



Lynn S. Bickley

BATES' Guide to
Physical
Examination
AND History Taking

THIRTEENTH EDITION

 Wolters Kluwer



Lynn S. Bickley

BATES' Guide to
Physical
Examination
AND History Taking

THIRTEENTH EDITION

 Wolters Kluwer

BATES' Guide to Physical Examination AND History Taking

THIRTEENTH EDITION

Lynn S. Bickley, MD, FACP

Clinical Professor of Internal Medicine
School of Medicine
University of New Mexico
Albuquerque, New Mexico

Peter G. Szilagyi, MD, MPH

Professor of Pediatrics and Executive Vice-Chair
Department of Pediatrics
University of California at Los Angeles (UCLA)
Los Angeles, California

Richard M. Hoffman, MD, MPH, FACP

Professor of Internal Medicine and Epidemiology
Director, Division of General Internal Medicine
University of Iowa Carver College of Medicine
Iowa City, Iowa

Guest Editor

Rainier P. Soriano, MD

Associate Professor of Medical Education, Geriatrics and Palliative
Medicine
Brookdale Department of Geriatrics and Palliative Medicine

Associate Dean of Curriculum and Clinical Competence
Icahn School of Medicine at Mount Sinai
New York, New York



Philadelphia • Baltimore • New York • London
Buenos Aires • Hong Kong • Sydney • Tokyo

Acquisitions Editor: Crystal Taylor
Development Editor: Andrea Vosburgh
Freelance Development Editor: Kelly Horvath
Editorial Coordinator: Emily Buccieri
Editorial Assistant: Parisa Saranj
Marketing Manager: Phyllis Hitner
Senior Production Project Manager: Alicia Jackson
Team Lead, Design: Stephen Druding
Art Director, Illustration: Jennifer Clements
Illustrator: Body Scientific International
Photography: Thibodeau Media Group
Manufacturing Coordinator: Margie Orzech
Prepress Vendor: Aptara, Inc.

Thirteenth Edition

Copyright © 2021 Wolters Kluwer.

Copyright © 2017 Wolters Kluwer. Copyright © 2013, 2009 by Wolters Kluwer Health/Lippincott Williams & Wilkins. Copyright © 2007, 2003, 1999 by Lippincott Williams & Wilkins. Copyright © 1995, 1991, 1987, 1983, 1979, 1974 by J. B. Lippincott Company. All rights reserved. This book is protected by copyright. No part of this book may be reproduced or transmitted in any form or by any means, including as photocopies or scanned-in or other electronic copies, or utilized by any information storage and retrieval system without written permission from the copyright owner, except for brief quotations embodied in critical articles and reviews. Materials appearing in this book prepared by individuals as part of their official duties as U.S. government employees are not covered by the above-mentioned copyright. To request permission, please contact Wolters Kluwer at Two Commerce Square, 2001 Market Street, Philadelphia, PA 19103, via email at permissions@lww.com, or via our website at shop.lww.com (products and services).

9 8 7 6 5 4 3 2 1

Printed in China

Library of Congress Cataloging-in-Publication Data

Names: Bickley, Lynn S., author. | Szilagyi, Peter G., author. | Hoffman, Richard M., author. | Soriano, Rainier P., editor.

Title: Bates' guide to physical examination and history taking / Lynn S. Bickley, Peter G. Szilagyi, Richard M. Hoffman ; guest editor, Rainier P. Soriano.

Other titles: Guide to physical examination and history taking

Description: Thirteenth edition. | Philadelphia: Wolters Kluwer, [2021] | Includes bibliographical references and index. | Summary: "The thirteenth edition of Bates' Guide to Physical Examination and History Taking is your comprehensive guide to learning to effectively conduct the health interview and physical examination. This section introduces you to the features and learning tools that will lead to successful health assessments, regional examinations, and working with special patient populations. At the start of every chapter, you will see a list of additional learning resources that

complement the book in order to build your knowledge and confidence in history taking and examination. The Bates' Visual Guide to Physical Examination offers over more than 8 hours of video content and delivers head-to-toe and systems-based physical examination techniques. When used alongside the book, you have a complete learning solution for preparedness for the boards and patient encounters"— Provided by publisher.

Identifiers: LCCN 2020019448 | ISBN 9781496398178 (paperback)

Subjects: MESH: Physical Examination—methods | Medical History Taking—methods

Classification: LCC RC76 | NLM WB 205 | DDC 616.07/54—dc23

LC record available at <https://lcn.loc.gov/2020019448>

This work is provided “as is,” and the publisher disclaims any and all warranties, express or implied, including any warranties as to accuracy, comprehensiveness, or currency of the content of this work.

This work is no substitute for individual patient assessment based upon healthcare professionals' examination of each patient and consideration of, among other things, age, weight, gender, current or prior medical conditions, medication history, laboratory data and other factors unique to the patient. The publisher does not provide medical advice or guidance and this work is merely a reference tool. Healthcare professionals, and not the publisher, are solely responsible for the use of this work including all medical judgments and for any resulting diagnosis and treatments.

Given continuous, rapid advances in medical science and health information, independent professional verification of medical diagnoses, indications, appropriate pharmaceutical selections and dosages, and treatment options should be made and healthcare professionals should consult a variety of sources. When prescribing medication, healthcare professionals are advised to consult the product information sheet (the manufacturer's package insert) accompanying each drug to verify, among other things, conditions of use, warnings and side effects and identify any changes in dosage schedule or contraindications, particularly if the medication to be administered is new, infrequently used or has a narrow therapeutic range. To the maximum extent permitted under applicable law, no responsibility is assumed by the publisher for any injury and/or damage to persons or property, as a matter of products liability, negligence law or otherwise, or from any reference to or use by any person of this work.

shop.lww.com

*This book is dedicated to you, the ever-constant student, teacher,
and practitioner of this continuously evolving art and science of
medicine.*

Faculty Reviewers and Additional Contributors

GEORGE A. ALBA, MD

Instructor, Pulmonary and Critical Care Medicine
Department of Medicine
Massachusetts General Hospital
Harvard Medical School
Boston, Massachusetts

CATHERINE A. BIGELOW, MD

Maternal-Fetal Medicine Subspecialist
Minnesota Perinatal Physicians
Allina Health
Minneapolis, Minnesota

Y. JULIA CHEN, MD

Clinical Fellow
Department of Pediatric Surgery
Johns Hopkins University School of Medicine
Baltimore, Maryland

SUZANNE B. COOPEY, MD

Assistant Professor, Harvard University Faculty of Medicine
Division of Surgical Oncology
Massachusetts General Hospital
Boston, Massachusetts

CHRISTOPHER T. DOUGHTY, MD

Instructor, Neurology
Department of Neurology, Division of Neuromuscular Disorders
Harvard Medical School/Brigham and Women's Hospital
Boston, Massachusetts

RALPH P. FADER, MD

Child and Adolescent Psychiatry Fellow
Department of Psychiatry
New York-Presbyterian
New York, New York

RAISA GAO, MD, FACOG

Assistant Professor
Department of Obstetrics, Gynecology, and Reproductive Science
Icahn School of Medicine at Mount Sinai
New York, New York

SARAH GUSTAFSON, MD

Assistant Clinical Professor, Pediatrics
Division of Pediatric Hospital Medicine, Harbor-UCLA
David Geffen School of Medicine at UCLA
Los Angeles, California

ALEXANDER R. LLOYD, MD

Resident Physician
Department of Physical Medicine and Rehabilitation
University of Pittsburgh Medical Center
Pittsburgh, Pennsylvania

CHRISTOPHER C. LO, MD

Instructor
Stein and Doheny Eye Institutes, Department of Orbital and Oculofacial
Plastic Surgery
University of California at Los Angeles
Los Angeles, California

S. ANDREW MCCULLOUGH, MD

Assistant Professor, Clinical Medicine
Assistant Director, Graphics Laboratory
Department of Medicine, Division of Cardiology
Weill Cornell Medicine
New York, New York

MATTHEW E. POLLARD, MD

Fellow, Male Reproductive Medicine and Surgery
Scott Department of Urology
Baylor College of Medicine
Houston, Texas

KATELYN O. STEPAN, MD

Fellow, Head and Neck Surgical Oncology and Microvascular
Reconstruction
Otolaryngology—Head and Neck Surgery
Washington University School of Medicine in St. Louis
St. Louis, Missouri

JOSEPH M. TRUGLIO, MD, MPH

Assistant Professor of Internal Medicine, Pediatrics and Medical Education
Program Director, Internal Medicine and Pediatrics Residency
Departments of Internal Medicine and Pediatrics
Icahn School of Medicine at Mount Sinai
New York, New York

ADDITIONAL CONTRIBUTORS

PAUL J. CUMMINS, PhD

Assistant Professor, Medical Education
Department of Medical Education, The Bioethics Program
Icahn School of Medicine at Mount Sinai
New York, New York

ROCCO M. FERRANDINO, MD, MSCR

Resident Physician
Department of Otolaryngology—Head and Neck Surgery

Icahn School of Medicine at Mount Sinai
New York, New York

DAVID W. FLEENOR, STM

Director of Education, Center for Spirituality and Health
Icahn School of Medicine at Mount Sinai
New York, New York

BEVERLY A. FORSYTH, MD

Associate Professor of Medicine, Infectious Diseases and Medical
Education
Medical Director of the Morchand Center for Clinical Competence
Division of Infectious Diseases and Department of Medical Education
Icahn School of Medicine at Mount Sinai
New York, New York

NADA GLIGOROV, PHD

Associate Professor, Medical Education
Department of Medical Education, The Bioethics Program
Icahn School of Medicine at Mount Sinai
New York, New York

JOANNE R. HOJSAK, MD

Professor, Pediatrics and Medical Education
Director, Pediatric LifeLong Care Team
Pediatric Critical Care/Mount Sinai Kravis Children's Hospital
Icahn School of Medicine at Mount Sinai
New York, New York

SCOTT JELINEK, MD, MED, MPH

Resident Physician
Department of Pediatrics
Icahn School of Medicine at Mount Sinai
New York, New York

GISELLE N. LYNCH, MD

Resident Physician

Department of Ophthalmology
New York Eye and Ear Infirmary of Mount Sinai
New York, New York

ANTHONY J. MELL, MD, MBA

Resident Physician
Boston Combined Residency Program
Boston Children's Hospital and Boston Medical Center
Boston, Massachusetts

ANN-GEL S. PALERMO, DRPH, MPH

Associate Professor
Associate Dean for Diversity and Inclusion in Biomedical Education
Department of Medical Education
Office for Diversity and Inclusion
Icahn School of Medicine at Mount Sinai
New York, New York

KATHERINE A. ROZA, MD

Staff Physician
Northwell Health House Calls Program
Zucker School of Medicine at Hofstra/Northwell
New Hyde Park, New York

ANNETTY P. SOTO, DMD

Clinical Assistant Professor and Team Leader
Division of General Dentistry
Department of Restorative Dental Sciences
University of Florida College of Dentistry
Gainesville, Florida

MITCHELL B. WICE, MD

Integrated Geriatric and Palliative Care Fellow
Brookdale Department of Geriatrics and Palliative Medicine
Icahn School of Medicine at Mount Sinai
New York, New York

STUDENT CONTRIBUTORS

EMILY N. TIXIER, BA

Medical Student

Icahn School of Medicine at Mount Sinai

New York, New York

ISAAC WASSERMAN, MPH

Medical Student

Icahn School of Medicine at Mount Sinai

New York, New York

Preface

For more than 40 years, *Bates' Guide to Physical Examination and History Taking* has been the singular authoritative source for students of medicine, nursing, and rehabilitation and others who are learning the skills of an effective, safe, and efficient patient clinical encounter. It also has been the preferred textbook of clinical skills program directors and educators in the United States.¹ Since its inception by Drs. Barbara Bates and Robert Hoekelman in 1974, topics relating to the physical examination and the clinical interview have served as the core content of the textbook for teaching and learning clinical skills. The thirteenth edition marks a significant expansion of the scope of the textbook to include the remaining critical components and features of the clinical encounter and now comprises 27 chapters. As authors, we remain committed to providing you with the critical concepts and frameworks you will need to understand and retain material as you encounter abundant new evidence supporting the techniques of examination, interviewing, health promotion, and disease prevention.

New Content and Features

The thirteenth edition has new and expanded content as well as unique features to facilitate student learning and clinical skills education.

- Six new chapters expand the scope of the textbook to better delineate all aspects of clinical skills training and education.
- The opening chapter now focuses on the patient encounter, including critical elements such as the use of preferred names, gender pronouns, the approach to special populations including persons who are differently

abled, and discussions of LGBTQ health medical ethics and racism in health care.

- Frameworks of advance communication and interpersonal skills are expanded, including communicating difficult news using SPIKES and Ask-Tell-Ask methods; motivational interviewing and teach-back methods in patient communication; and the SBAR method for interprofessional communication.
- A stepwise approach to the process of clinical reasoning includes an emphasis on the use of illness scripts and semantic qualifiers and the development of summary statements with illustrative examples.
- A key regional chapter, Head and Neck, is subdivided into smaller chapters for a more focused understanding of its component organ systems and their pathophysiologic interconnectedness.
- General health maintenance screening and counseling topics are organized into a single chapter for easy access that includes informative tables of updated recommendations.
- All regional chapters follow a uniform template that facilitates locating critical information.
- Key terms commonly discussed in clinical rounds and rotations are highlighted in **bold text** throughout the textbook, and their “must-know” definitions are located in a glossary available in the eBook.
- Summary checklists of key physical examination steps are included in the regional examination chapters for review purposes.
- Many of the figures are new or provided with more descriptive captions.
- For the first time, all textboxes are numbered to make them easier to locate and reference in both the print and electronic editions.

Organization

The book comprises three units: *Foundations of Health Assessment*, *Regional Examinations*, and *Special Populations*.

Unit 1, *Foundations of Health Assessment*, consists of chapters that follow a logical sequence beginning with an overview of the components of the patient encounter, followed by important concepts in assessment of clinical evidence and clinical decision making.

- **Chapter 1**, *Approach to the Clinical Encounter*, features the sequence of the key elements of the clinical encounter using the Enhanced Calgary-Cambridge Guides as a framework. This chapter also includes general approaches to establish rapport with different age groups and persons with varying physical and sensory abilities. It also includes foundational concepts on social determinants of health, medical ethics, and bias in health care.
- **Chapter 2**, *Interviewing, Communication, and Interpersonal Skills*, presents the techniques of skilled and advanced interviewing. Expanded topics include informed consent, working with medical interpreters, discussing advance directives, and disclosing serious news. This chapter also provides approaches to challenging patient behavior and situations.
- **Chapter 3**, *Health History*, describes the components of the health history and effective interviewing techniques for eliciting the patient's history. Differences between comprehensive and focused health history taking are also discussed. Techniques for transforming information gathered in the interview into the structured format of the written health history are also described. There are expanded discussions of the sexual health history and the SBIRT (Screening, Brief Intervention, and Referral to Treatment) model for behavioral modification as well as general approaches to tailoring the health history for specific patient situations. **Chapter 3** also presents guidelines for creating a clear, succinct, and well-organized patient record including helpful templates for constructing the History of Present Illness.
- **Chapter 4**, *Physical Examination*, provides a model for sequencing the art and science of the physical examination that optimizes patient comfort. This new chapter includes a section of required equipment and their descriptions as well as guidance for modifying the examination for various care sites and situations.

- **Chapter 5, *Clinical Reasoning, Assessment, and Plan***, was expanded and rewritten for the thirteenth edition by Drs. Rainier Soriano and Joseph Truglio. It provides a discussion of the basic steps of the clinical reasoning process highlighted by key concepts of the use of illness scripts, semantic qualifiers, and the construction of summary statements (problem identification). Helpful memory aids and illustrative examples are also provided to help students master this complex skill of synthesizing information gathered from the clinical interview and physical examination to develop an assessment and plan. The chapter also provides guidance on giving oral presentations of your patient and their clinical findings.
- **Chapter 6, *Health Maintenance and Screening***, is one of the new chapters written for the thirteenth edition by Drs. Richard Hoffman and Rainier Soriano and organizes the various general health recommendations for screening and counseling from the U.S. Preventive Services Task Force (USPSTF) into a single chapter.
- **Chapter 7, *Evaluating Clinical Evidence***, was streamlined for this edition by Dr. Richard Hoffman and clarifies key concepts to ensure student understanding of the use of history and physical examination as diagnostic tests; tools for evaluating diagnostic tests such as sensitivity, specificity, positive and negative predictive values, and likelihood ratios; types of studies that inform recommendations for health promotion; and an approach to critical appraisal of clinical literature and types of bias.

Unit 2, *Regional Examinations*, covers the regional examinations from head to toe. The 17 chapters in this unit were reorganized and thoroughly updated. They contain a review of anatomy and physiology, the common symptoms encountered in the health history, detailed descriptions and images of techniques of examination, a sample written record, and comparative tables of abnormalities, and they conclude with extensive references from the recent clinical literature. Important topics for health promotion and counseling were moved to the end of the chapter for a more focused understanding of these complex topics. Chapters with the most significant revisions are highlighted below.

- **Chapter 8, *General Survey, Vital Signs, and Pain***, provides updates on home and ambulatory blood pressure monitoring and features new

illustrations for height, weight, and temperature determinations.

- **Chapter 9**, *Cognition, Behavior, and Mental Status*, was substantially revised to focus on common mental health concerns in primary care settings. Updates on neurocognitive disorders according to the *Diagnostic and Statistical Manual of Mental Disorders*, 5th Edition (DSM-5) are also included.
- **Chapter 10**, *Skin, Hair, and Nails*, continues the framework for assessing common lesions and abnormalities from previous editions and now includes illustrations of primary lesions.
- **Chapter 11**, *Head and Neck*; **Chapter 12**, *Eyes*; **Chapter 13**, *Ears and Nose*; and **Chapter 14**, *Throat and Oral Cavity* are new chapters subdivided from a single chapter in previous editions. These individual chapters provide a more focused understanding of their component organ systems and their pathophysiologic interconnectedness.
- **Chapter 23**, *Musculoskeletal System*, contains a more systematic approach to the musculoskeletal examination, and each discussion of the regional joint follows the Look-Feel-Move method.

Other notable features include discussion of updated screening guidelines for breast cancer, prostate cancer, and colon cancer as well as updated information on sexually transmitted infections and their prevention.

Unit 3, *Special Populations*, includes chapters covering stages in the life cycle—infancy through adolescence, pregnancy, and aging.

- **Chapter 25**, *Children: Infancy Through Adolescence*, was reorganized to highlight the different stages in pediatric development. Additional content includes assessment and discussion of LGBTQ youth as well as the many tables and figures that highlight key concepts.
- **Chapter 26**, *Pregnant Woman*, expands on key information regarding health promotion and counseling topics from the American College of Obstetricians and Gynecologists (ACOG) and USPSTF such as nutrition, substance abuse, intimate partner violence, and postpartum depression.

- **Chapter 27, *Older Adult***, presents updated information on frailty, when to screen, immunizations and cancer screening, the spectrum of cognitive decline and its screening; differentiation of the 3Ds (dementia, delirium, and depression), and inclusion of the updated Beers Criteria® for Potentially Inappropriate Medication Use in Older Adults from the American Geriatrics Society (AGS).

Additional Resources

Bates' Pocket Guide to Physical Examination and History Taking

As a companion to Bates' thirteenth edition, we recommend *Bates' Pocket Guide to Physical Examination and History Taking, Ninth edition*. The *Pocket Guide* is an abbreviated version of the Bates' thirteenth edition textbook, which is designed for portability and convenience at the point of care. Return to the textbook whenever more comprehensive study and understanding are needed. New to the *Pocket Guide* are useful clinical algorithms for commonly occurring concerns to assist in diagnostic reasoning and plan of care.

Bates' Visual Guide to Physical Examination

Bates' Visual Guide to Physical Examination (www.batesvisualguide.com) is a key adjunct for mastering the many techniques of physical examination, featuring 18 volumes of head-to-toe and systems-based physical examination videos along with 15 clinical skills videos that prepare students for the Objective Structured Clinical Examinations (OSCEs). We encourage students to study the written chapters and videos in tandem, often numerous times.

The physical examination videos depict experienced clinicians conducting each of the regional examinations and demonstrate visually the varying techniques of inspection, palpation, percussion, and auscultation in the regional examinations and special populations.

For students preparing for clinical testing, the 15 OSCE videos show students evaluating patients with common clinical problems in standard OSCE formats, interspersed with questions to guide learning key points. These OSCEs cover:

- 1. Chest Pain**
- 2. Abdominal Pain**
- 3. Sore Throat**
- 4. Knee Pain**
- 5. Cough**
- 6. Vomiting**
- 7. Amenorrhea**
- 8. Falls**
- 9. Back Pain**
- 10. Shortness of Breath**
- 11. Shoulder Pain**
- 12. Child and Adolescent Asthma**
- 13. Headache**
- 14. Child and Adolescent Obesity**
- 15. Memory Loss**

New content continues to be added to *Bates' Visual Guide*, including upcoming videos on how to interview new patients as well as on effective communication.

¹Uchida T, Achike FI, Blood AD, et al. Resources used to teach the physical exam to preclerkship medical students: results of a national survey. *Acad Med*. 2018;93(5):736–741.

Acknowledgments

Bates' Guide to Physical Examination and History Taking, now in its thirteenth edition, spans an evolution of five decades. Drs. Barbara Bates and Robert Hoekelman launched the first edition in 1974 as a hands-on manual for medical and advanced practice nursing students learning the techniques of regional examination for adults and children. They devised the classic format of the *Bates' Guide* still present today—black explanatory text in the major column, examples of abnormalities in red in the minor column, and comparative tables of abnormalities at the end of each chapter. Dr. Lynn S. Bickley has been chief editor and author since the seventh edition, joined by Dr. Peter L. Szilagyi for the eighth edition. Drs. Bickley and Szilagyi have made continuous innovations to ensure that each edition provides clear and current text for students and teachers of the physical examination and history taking, including sections on health promotion and counseling; colored photographs and illustrations; chapters on clinical reasoning, vital signs, behavior and mental status, and the older adult; and extensive references to clinical evidence from the medical literature. In the twelfth edition, Dr. Richard M. Hoffman joined the author team, providing expertise in complex concepts governing evaluation of clinical evidence and clinical guidelines in health promotion and counseling.

For our thirteenth edition, we introduce with pleasure and esteem our guest editor, Dr. Rainier Soriano, Associate Professor and Associate Dean of Curriculum and Clinical Competence at the Icahn School of Medicine at Mount Sinai. Observing our tradition of making the *Bates' Guide* ever more useful to our students and teachers, Dr. Soriano has invigorated this edition with a well-constructed reorganization and notable content expansion that

covers the full range of clinical skills essential for mastery of patient assessment. Readers will now find separate chapters in Unit 1, Foundations of Health Assessment, that address the Approach to the Clinical Encounter; Interviewing, Communication, and Interpersonal Skills; the Health History; the Physical Examination; Clinical Reasoning; Health Maintenance and Screening; and Evaluating Clinical Evidence. Highlights of these chapters include new content on the approach to the patient, such as use of gender pronouns, advanced communication skills, and motivational interviewing; helpful illness scripts that clarify the steps of clinical reasoning and related documentation; and guidelines for health maintenance and screening now gathered in a single chapter. Tools for evaluating clinical evidence and using the history and physical examination as diagnostic tests are updated and streamlined. In Unit 2, Regional Examinations, Dr. Soriano has given each chapter an easy-to-access and consistent format as well as updated content, tables, and references. Of note, to facilitate student learning, there are now individual chapters for examination of the head and neck, the eyes, the ears and nose, and the throat and oral cavity as well as chapters with revised approaches to assessing mental status and the musculoskeletal system. Look for new content in Unit 3, Special Populations, that features the different stages of pediatric development, American College of Obstetricians and Gynecologists (ACOG) and U.S. Preventive Services Task Force recommendations for healthy pregnancies, and comprehensive information for assessing older adults. As a leader in medical education, Dr. Soriano brings additional talents to Bates' thirteenth edition as Associate Editor for MedEdPORTAL's *Journal of Teaching and Learning Resources*; author of the case-based *Fundamentals of Geriatric Medicine* for medical students; and primary lead for clinical skills courses, clinical clerkships, and skills preparatory courses for licensure.

Each edition of the *Bates' Guide* builds on an extensive review process, with many thanks due. The authors elicit intensive chapter critiques and updates from faculty at health sciences schools and academic medical centers across the country. These individuals are chosen not only for their expertise in the field but also for their critical place in the frontlines of direct patient care and their familiarity with current student clinical skills education. We are truly indebted to our colleagues: George A. Alba, MD ([Chapter 1, Approach to the Clinical Encounter](#)); Catherine Bigelow, MD ([Chapter 26,](#)

Pregnant Woman); Julia Chen, MD ([Chapter 19](#), *Abdomen*); Suzanne Brooks Coopey, MD ([Chapter 16](#), *Cardiovascular System*); Christopher T. Doughty, MD ([Chapter 24](#), *Nervous System*); Ralph Parker Fader, MD ([Chapter 10](#), *Skin, Hair, and Nails*); Raisa Gao, MD ([Chapter 21](#), *Female Genitalia*); Sarah Gustafson, MD ([Chapter 25](#), *Children: Infancy Through Adolescence*); Alexander Lloyd, MD ([Chapter 23](#), *Musculoskeletal System*); Christopher Lo, MD ([Chapter 12](#), *Eyes*); S. Andrew McCullough, MD ([Chapter 17](#), *Peripheral Vascular System* and [Chapter 18](#), *Breasts and Axillae*); Matthew Pollard, MD ([Chapter 22](#), *Anus, Rectum, and Prostate*); Katelyn Ostendorf Stepan, MD ([Chapter 13](#), *Ears and Nose* and [Chapter 14](#), *Throat and Oral Cavity*); and Joseph Truglio, MD ([Chapter 5](#), *Clinical Reasoning, Assessment, and Plan*).

To compose and produce the *Bates' Guide* requires the deft touch of a maestro. Newly revised chapters must be reviewed, author queries issued and answered, and photos and illustrations checked and rechecked for teaching style and accuracy. Text, textboxes, examples of abnormalities, and images all must be carefully aligned. Each page is designed to hold reader appeal, highlight key points, and facilitate student learning. For her untiring craft and dedication, we especially thank our Development Editor, Kelly Horvath, who has woven these many strands into a coherent and exemplary text and prepared the book for the compositor, Aptara, who turned complex text documents into corrected print proofs ready for publication. We also would like to acknowledge the following: Andrea Vosburgh, Development Editor, and Emily Buccieri, Editorial Coordinator at Wolters Kluwer, for their incredible support throughout this edition; Jennifer Clements, Art Director at Wolters Kluwer, who created and provided updated and meticulous illustrations; and Crystal Taylor who has been an astute Senior Editor of Acquisitions for the Bates' Suite of teaching materials, contracting, and marketing. The publishing team brings invaluable talent to the tradition of excellence that has made the *Bates' Guide* a premier text for students learning the time-honored skills of patient assessment and care.

How To Use

Bates' Guide to Physical Examination and History Taking

The thirteenth edition of *Bates' Guide to Physical Examination and History Taking* is your comprehensive guide to learning to effectively conduct the health interview and physical examination. This section introduces you to the features and learning tools that will lead to successful health assessments, regional examinations, and working with special patient populations.

At the start of every chapter, you will see a list of additional learning resources that complement the book in order to build your knowledge and confidence in history taking and examination. The *Bates' Visual Guide to Physical Examination* offers over more than 8 hours of video content and delivers head-to-toe and systems-based physical examination techniques. When used alongside the book, you have a complete learning solution for preparedness for the boards and patient encounters.

Key Terms—NEW!

These terms, highlighted in **bold text**, are frequently asked in clinical rounds and rotations and worth remembering. These “must-know” definitions are also compiled in a glossary section available in the eBook.

The **left ventricle** (LV), behind the RV and to the left, forms the left lateral margin of the heart (see Fig. 16-1). Its tapered inferior tip is often termed the **cardiac apex**. It is clinically important because it produces the apical impulse, identified during palpation of the precordium as the **point of maximal impulse** (PMI). This impulse locates the left border of the heart and is normally found in the fifth intercostal space as or just medial to the left midclavicular line (or 7 to 9 cm lateral to the midsternal line). In supine patients, the diameter of the PMI is approximately 1 to 2.5 cm. The PMI is not always palpable, even in a healthy patient with a normal heart. Detection is affected by both the patient's body habitus and position during the examination.

Rarely, in **dextrocardia**, the PMI is located on the right side of the chest.

A PMI >2.5 cm is evidence of **left ventricular hypertrophy** (LVH), often seen in hypertension or dilated cardiomyopathy.

Clinical Pearls

Be sure to pay special attention to the clinical pearls, printed in **blue**. These clinical comments provide practical “pearls” that enhance your understanding of the assessment techniques.

Post Obstetric History. How many prior pregnancies has the patient had? How many were term deliveries, preterm deliveries, spontaneous and terminated or iatrogenic? Were there any complications from diabetes, hypertension, preeclampsia, intrauterine growth restriction, or preterm labor in any of the prior pregnancies? Were deliveries by vaginal delivery, assisted delivery (vacuum or forceps), or cesarean section? Were there any complications during labor and delivery such as large babies (fetal macrosomia), fetal distress, or emergency partum hemorrhage? Were prior deliveries complicated by shoulder dystocia or post-

A nomenclature for pregnancy outcomes has been developed and has evolved over time. It is often part of any oral or written communication related to a woman's reproductive history. **Gravidity** refers to the number of times that a woman has been pregnant, and **parity** is the number of times that she has given birth to a fetus to a viable age (≥ 24 gestational weeks), regardless of whether the child was born alive or was stillborn. For example, a woman who is described as “gravida 2, para 2” (G2P2) has had two pregnancies and two deliveries after 24 weeks, and a woman who is described as “gravida 2, para 0” (G2P0) has had two pregnancies, neither of which survived to a gestational age of 24 weeks.¹⁰

Parity is further broken down into **term deliveries**, **preterm deliveries**, **abortions** (spontaneous abortions and terminated pregnancies), and **living children**, which yields the mnemonic “TPAL” when listed in that order. A woman with two spontaneous losses prior to 20 weeks' gestation, three living children who were delivered at term, and a current pregnancy, would be referred to as “G6P3023.” One common error is to assign a multiple pregnancy, for example, twins, as a count of two for either gravidity or parity. In practice, each pregnancy receives only one count in any of the categories regardless of the number of fetuses, except for **living children**, when all are counted. So, for a first pregnancy with twins delivered at term, the correct designation is G1P1002.

Examples of Abnormalities

As in past editions, *Bates' Guide to Physical Examination and History Taking* offers an easy-to-follow two-column format with step-by-step examination techniques on the left and abnormalities with differential diagnoses on the right. As your skills progress, study the abnormal variants of common physical findings in the red *Examples of Abnormalities* column to deepen your knowledge of important clinical conditions.

EXAMPLES OF ABNORMALITIES

Excessive movement of any carpal bones, especially when painful, may suggest underlying ligament laxity or disruption that can result from trauma.

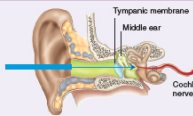
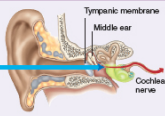
The MCPs are often boggy or tender in RA but are rarely involved in OA. Pain with compression also occurs in posttraumatic arthritis. Focal tenderness after trauma may suggest underlying fracture.

Bouchard nodes in the PIPs are a classic sign of OA. Heberden nodes, which are more common than Bouchard nodes, are similar bony swellings that develop in the DIPs of patients with OA (Fig. 23-38).

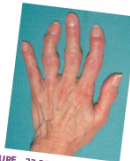

FIGURE 23-38. Heberden nodes (DIPs) and Bouchard nodes (PIPs) in a patient with classic hand osteoarthritis. (Modified from *Hallmyer JC, et al. Bates' Management of Pain*, 5th ed. Wolters Kluwer; 2019, Fig. 34-3.)

TABLE 13-4. Patterns of Hearing Loss

	Conductive Loss	Sensorineural Loss
		
Pathophysiology	External or middle ear disorder impairs sound conduction to inner ear. Causes include foreign body, otitis media, perforated eardrum, and otosclerosis of ossicles.	Inner ear disorder involves cochlear nerve and neuronal impulse transmission to the brain. Causes include loud noise exposure, inner ear infections, trauma, acoustic neuroma, congenital and familial disorders, and aging.
Usual Age of Onset	Childhood and young adulthood, up to age 40 yrs	Middle or later years
Ear Canal and Tympanic Membrane	Abnormality usually visible, except in otosclerosis	Problem not visible
Effects	Little effect on sound Hearing seems to improve in noisy environment Voice remains soft because inner ear and cochlear nerve are intact	Higher registers are lost, so sound may be distorted Hearing worsens in noisy environment Voice may be loud because hearing is difficult
Weber Test (in Unilateral Hearing Loss)	Base of tuning fork at vertex Sound lateralizes to impaired ear—room noise not well heard, so detection of vibrations improves	Base of tuning fork at vertex Sound lateralizes to good ear—inner ear or cochlear nerve damage impairs transmission to affected ear
Rinne Test	Base of tuning fork on mastoid bone; then prongs at external auditory meatus BC longer than or equal to AC (BC ≥ AC) While air conduction through the external or middle ear is impaired, vibrations through bone bypass the problem to reach the cochlea.	Base of tuning fork on mastoid bone; then prongs at external auditory meatus AC longer than BC (AC > BC) The inner ear or cochlear nerve is less able to transmit impulses regardless of how the vibrations reach the cochlea. The normal pattern prevails.

To further sharpen your clinical acumen, turn to the end-of-chapter *Tables of Abnormalities*, which allow you to compare and contrast clinical conditions in a convenient table format with accompanying photographs and illustrations.



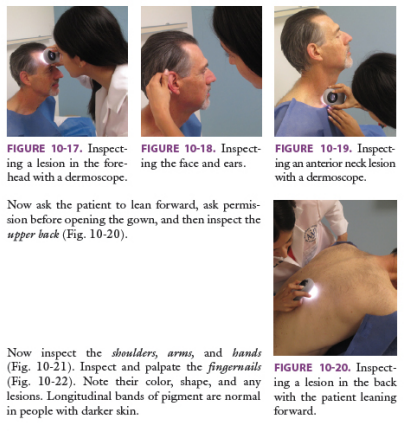

Key Components of the Examination Checklists—NEW!

The *Techniques of Examination* sections are now preceded by a listing of the *Key Components of the Examination* to serve as a checklist and guide.

Examination Techniques

This section is where you will learn the crucial and relevant examinations you will perform every day. Additional *Special Techniques* offer the examination approach for more uncommon conditions and special circumstances.

TECHNIQUES OF EXAMINATION

Key Components of the Cardiovascular Examination

- Note general appearance and measure blood pressure and heart rate.
- Estimate the level of jugular venous pressure.
- Auscultate the carotids (bruit) one at a time.
- Palpate the carotid pulse including carotid upstroke (amplitude, contour, timing) and presence of a thrill.
- Inspect the anterior chest wall (apical impulse, precordial movements).
- Palpate the precordium for any heaves, thrills, or palpable heart sounds.
- Palpate and locate the PMI or apical impulse.
- Palpate for a systolic impulse of the right ventricle, pulmonary artery, and aortic outflow tract areas on the chest wall.
- Auscultate S_1 and S_2 in six positions from the base to the apex.
- Identify physiologic and paradoxical splitting of S_2 .
- Auscultate and recognize abnormal sounds in early diastole, including an S_3 and OS of mitral stenosis and an S_4 later in diastole.
- Distinguish systolic and diastolic murmurs, using maneuvers when needed. If present, identify their timing, shape, grade, location, radiation, pitch, and quality.

HEALTH PROMOTION AND COUNSELING: EVIDENCE AND RECOMMENDATIONS

Important Topics for Health Promotion and Counseling

- Oral health
- Oral and pharyngeal cancer

Oral Health

Clinicians should play an active role in promoting oral health because it is integral to an individual's overall health and well-being. Up to 19% of children aged 5 to 19 years have untreated caries, as do about 91% of adults aged 20 to 64 years. Dental caries among adults aged 35 to 64 years were higher (94% to 97%) compared with adults aged 20 to 34 years (82%). Nearly 19% of those older than age 60 years have no teeth at all (*edentulous*).^{19,20}



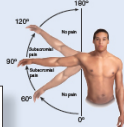
Nearly 50% of dentate adults aged 30 years and above have some form of periodontal disease, including 8.9% with severe disease.²¹ Risk factors for periodontal disease include low income, male sex at birth, smoking, diabetes, and poor oral hygiene.

Health Promotion and Counseling: Evidence and Recommendations Sections

General health maintenance screening, counseling, and immunization topics occur as the last sections in each chapter for easy access. Updated recommendations are provided in helpful boxes.

Photographs and Illustrations

The art program includes detailed, full-color photographs, drawings, and diagrams, some new or revised, to further illustrate key points in the text. They will enhance your learning potential by providing accurate and realistic representations.

REGIONAL JOINT EXAMINATIONS		EXAMPLES OF ABNORMALITIES	
Box 23-9. Special Maneuvers for Examining the Shoulder Joint			
Structure ²³⁻²⁶	Maneuver/ Type of Test		
Acromioclavicular Joint	Crossover or crossed-body adduction test. Adduct the patient's arm across the chest.		Pain with adduction is a positive test, with a positive LR of 3.7. Acromioclavicular joint tenderness and compression tenderness have low LR, so are not diagnostically helpful. ²³
Overall Shoulder Rotation	Apply scratch test. Ask the patient to touch the opposite scapula using the two motions shown below.		Pain during these maneuvers suggests a rotator cuff disorder or adhesive capsulitis.
Rotator Cuff Pain Provocation Tests	Pointful arc test: Fully abduct the patient's arm from 0° to 180°.		Shoulder pain from 60° to 120° is a positive test for a subacromial impingement/rotator cuff tendinitis disorder, with a positive LR of 3.7 and a helpful negative LR of 0.36.

Each figure has a figure number and caption to make the figures easier to find and understand.



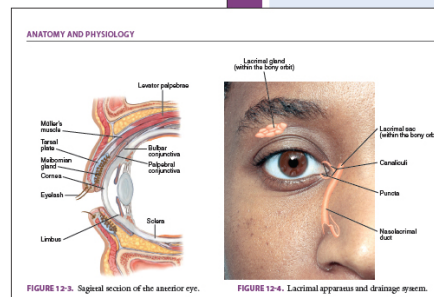

Box 17-1. Atherosclerotic Plaque Formation

- In atherosclerotic plaques, there is a proliferation of smooth muscle cells and extracellular matrix that breaches the endothelial lining.
- Atherosclerotic plaques contain a fibrous cap of smooth muscle cells that overlies a necrotic lipid-rich core, vascular cells, and a wide range of immune cells and prothrombotic molecules.
- Inflammatory mediators that alter collagen repair and cap fibrosis are increasingly implicated in plaque rupture and plaque erosion, which expose thrombogenic factors in the plaque core to coagulation factors in the blood, resulting in overlying thrombus formation.
- If in the coronary arteries, these thrombi can result in acute myocardial infarction. If in the carotid arteries, the thrombi can dislodge and travel to the brain, resulting in stroke.

Numbered Boxes—NEW!

Helpful supplementary information in boxes is now numbered for easier location and reference.

Recording the Physical Examination of the Pregnant Woman

"32-year-old G3P1102 at 18 weeks' gestation by LMP presents to establish prenatal care. Pregnancy complicated by closely spaced pregnancies, prior iatrogenic preterm birth for preeclampsia, and prior cesarean delivery. Patient does not yet note fetal movement; denies contractions, vaginal bleeding, or leakage of fluids. On external examination, low-transverse cesarean scar is evident; fundus is palpable just below umbilicus. On internal examination, cervix is open to fingertip at the external os but closed at the internal os; cervix is 3 cm long; uterus enlarged to size consistent with 18-week gestation. Speculum examination shows leukorrhea with positive Chadwick sign. FHR by Doppler is between 140 and 145 BPM."

OR

"21-year-old G1P0 at 33 weeks' gestation as determined by 19-week ultrasound presents with chief complaint of decreased fetal movement. Pregnancy complicated by rare prenatal visits and homelessness. Patient reports minimal fetal movement over the last 24 hours; denies contractions, vaginal bleeding, or leakage of fluid. On external exam, a nontender gravid abdomen with no scars is noted; fundus is measured at 32 cm; fetus is vertex but not engaged in pelvis by Leopold maneuvers. On internal examination, cervix is closed, long, and high; speculum examination shows thin gray discharge with clue cells on wet mount. FHT by Doppler are between 155 and 160 BPM."

These findings describe the examination of a healthy pregnant woman at 18 weeks' gestation.

These findings describe the examination of a more complex presentation of a pregnant woman at 33 weeks' gestation.

Recording Your Findings

Constructing a well-organized clinical record must clearly display important clinical information and your clinical reasoning and plan. You will gain this skill and learn the descriptive vocabulary of physical findings in the *Recording Your Findings* section of each of the regional examination and special populations' chapters.

References

Consult the *References* at the end of the chapters to deepen your knowledge of important clinical conditions. The habit of searching the clinical literature will serve you and your patients well throughout your career.

REFERENCES

1. Minami Y, Kajimoto K, Sato N, et al. Third heart sound in hospitalized patients with acute heart failure: insights from the ATTEND study. *Int J Clin Pract*. 2015;69(8):820-828.
2. Shah SJ, Nakamura K, Marcus GM, et al. Association of the fourth heart sound with increased left ventricular end-diastolic stiffness. *J Card Fail*. 2008;14(5):431-436.
3. O'Garra P, Loscalzo J. Chapter 267: Physical examination of the cardiovascular system. In: Kasper DL, Fauci AS, Hauser SL, et al. *Harrison's Principles of Internal Medicine*. 19th ed. New York: McGraw-Hill; 2015.
4. Yancy CW, Jessup M, Bozkurt B, et al. 2013 AACE/AHA Guideline for the Management of Heart Failure. *J Am College Cardiol*. 2013;62:e148.
5. Vinayak AG, Levitt J, Gehlbach B, et al. Usefulness of the external jugular vein examination in detecting abnormal central venous pressure in critically ill patients. *Arch Intern Med*. 2006;166(19):2132-2137.
6. Schorr R, Johnson K, Wan J, et al. The prognostic significance of asymptomatic carotid bruits in the elderly. *J Gen Intern Med*. 1998;13(2):86-90.
7. McConaghy JR, Ora RS. Outpatient diagnosis of acute chest pain in adults. *Am Fam Physician*. 2013;87(3):177-182.
8. Mozaffarian D, Benjamin EJ, Go AS, et al. Heart disease and stroke statistics—2016 update: a report from the American Heart Association. *Circulation*. 2016;133(4):e38-e360.
9. O'Garra P, Kushner PG, Acemian DO, et al. 2013 ACCF/AHA Guideline for the management of ST-elevation myocardial infarction: a report of the American College of Cardiology Foundation/American Heart Association Task Force on Practice Guidelines. *J Am College Cardiol*. 2013;61(4):e78-e140.
10. Abrams J. Chronic stable angina. *N Engl J Med*. 2005;352(24):2524-2533.
11. Clark AL, Cleland JG. Causes and treatment of oedema in patients with heart failure. *Nat Rev Cardiol*. 2013;10(3):156-170.
12. Shah MG, Cho S, Atwood JE, et al. Peripheral edema due to heart disease: diagnosis and outcome. *Clin Cardiol*. 2006;29(1):31-35.
13. Clark D 3rd, Ahmed MI, Dell'Italia LJ, et al. An argument for revising the disappearing skill of cardiac auscultation. *Cleve Clin J Med*. 2012;79(8):536-537, 544.
14. Markel H. The stethoscope and the art of listening. *N Engl J Med*. 2006;354(6):551-553.
15. Vukanovic-Golep JM, Horanospian A, Criley SR, et al. Confidential testing of cardiac examination competency in cardiology and noncardiology faculty and trainees: a multicenter study. *Clin Cardiol*. 2010;33(12):738-745.
16. Wayne DB, Butler J, Cohen EK, et al. Setting defensible standards for cardiac auscultation skills in medical students. *Acad Med*. 2009;84(10 Suppl):S94-S96.
17. Marcus G, Vessey J, Jordan MV, et al. Relationship between accurate auscultation of a clinically useful third heart sound and level of experience. *Arch Intern Med*. 2006;166(6):617-622.
18. Johri AM, Durbin J, Newbigging J, et al. Canadian Society of Echocardiography Cardiac Point of Care Ultrasound Committee. Cardiac Point of Care Ultrasound: State of the Art in Medical School Education. *J Am Soc Echocardiogr*. 2018;31(7):749-760.
19. McGee S. *Evidence-based Physical Diagnosis*. 4th ed. Philadelphia, PA: Saunders; 2018.
20. The Rational Clinical Examination Series. *JAMA*. Available at <http://jamaevidence.mhmedical.com/book.aspx?bookID=845>. Accessed July 5, 2018.

Contents

Faculty Reviewers and Additional Contributors

Preface

Acknowledgments

How To Use Bates' Guide to Physical Examination and History Taking

UNIT 1

Foundations of Health Assessment

CHAPTER 1

Approach to the Clinical Encounter

FOUNDATIONAL SKILLS ESSENTIAL TO THE CLINICAL ENCOUNTER

APPROACH TO THE CLINICAL ENCOUNTER

STRUCTURE AND SEQUENCE OF THE CLINICAL ENCOUNTER

Stage 1: Initiating the Encounter

Stage 2: Gathering Information

Stage 3: Performing the Physical Examination

Stage 4: Explaining and Planning

Stage 5: Closing the Encounter

DISPARITIES IN HEALTH CARE

Social Determinants of Health

Racism and Bias

Cultural Humility

OTHER MAJOR CONSIDERATIONS

Spirituality

Medical Ethics

REFERENCES

CHAPTER 2

Interviewing, Communication, and Interpersonal Skills

FUNDAMENTALS OF SKILLED INTERVIEWING

Active or Attentive Listening
Guided Questioning
Empathic Responses
Summarization
Transitions
Partnering
Validation
Empowering the Patient
Reassurance

APPROPRIATE VERBAL COMMUNICATION

Use Understandable Language
Use Nonstigmatizing Language

APPROPRIATE NONVERBAL COMMUNICATION

OTHER CONSIDERATIONS IN COMMUNICATION AND INTERPERSONAL SKILLS

Broaching Sensitive Topics
Informed Consent
Working with a Medical Interpreter
Advance Directives
Disclosing Serious News
Motivational Interviewing
Interprofessional Communication

CHALLENGING PATIENT SITUATIONS AND BEHAVIORS

Patient Who Is Silent
Patient Who Is Talkative
Patient with Confusing Narrative
Patient with Altered State or Cognition
Patient with Emotional Lability
Patient Who Is Angry or Aggressive
Patient Who Is Flirtatious
Patient Who Is Discriminatory
Patient with Hearing Loss
Patient with Low or Impaired Vision
Patient with Limited Intelligence
Patient Burdened by Personal Problems
Patient Who Is Nonadherent

Patient with Low Literacy
Patient with Low Health Literacy
Patient with Limited Language Proficiency
Patient with Terminal Illness or Who Is Dying

BEING PATIENT-CENTERED IN COMPUTERIZED CLINICAL SETTINGS
LEARNING COMMUNICATION SKILLS FROM STANDARDIZED PATIENTS
REFERENCES

CHAPTER 3

Health History

HEALTH HISTORY

Different Kinds of Health Histories
Determining the Scope of Your Patient Assessment: Comprehensive or Focused?
Subjective versus Objective Data

COMPREHENSIVE ADULT HEALTH HISTORY

Initial Information
Chief Complaint
History of Present Illness
Past Medical History
Family History
Personal and Social History
Review of Systems

RECORDING YOUR FINDINGS

MODIFICATION OF THE CLINICAL INTERVIEW FOR VARIOUS CLINICAL SETTINGS

Ambulatory Care Clinic
Emergency Care
Intensive Care Unit
Nursing Home
Home

REFERENCES

CHAPTER 3

Physical Examination

ROLE OF THE PHYSICAL EXAMINATION IN THE ERA OF TECHNOLOGY

DETERMINING SCOPE OF THE PHYSICAL EXAMINATION: COMPREHENSIVE OR FOCUSED?

Comprehensive Adult Physical Examination

HEAD-TO-TOE PHYSICAL EXAMINATION

General Survey
Vital Signs
Skin
Head, Eyes, Ears, Nose, Throat
Neck
Back
Posterior Thorax and Lungs
Breasts and Axillae
Anterior Thorax and Lungs
Cardiovascular System
Abdomen
Lower Extremities
Nervous System
Additional Examinations

ADAPTING THE PHYSICAL EXAMINATION: SPECIFIC PATIENT CONDITIONS

Patient on Bedrest
Patient Using a Wheelchair
Patient Who Is Postprocedure
Patient Who Is Obese
Patient in Pain
Patient on Special Precautions

RECORDING YOUR FINDINGS

REFERENCES

CHAPTER 5

Clinical Reasoning, Assessment, and Plan

CLINICAL REASONING: PROCESS

Basic Structure of the Clinical Reasoning Process
Clinical Diagnostic Errors

CLINICAL REASONING: DOCUMENTATION

Document the Problem Representation (Summary Statement)
Assessment and Plan

RECORDING YOUR FINDINGS

PROGRESS NOTE AND PATIENT PROBLEM LIST IN THE ELECTRONIC HEALTH RECORD

Patient Problem List

ORAL PRESENTATION

REFERENCES

CHAPTER 6

Health Maintenance and Screening

CONCEPT OF PREVENTIVE CARE

GUIDELINE RECOMMENDATIONS

U.S. Preventive Services Task Force Approach

Grading of Recommendations, Assessment, Development, and Evaluation

SCREENING

Basic Approach to Screening

BEHAVIORAL COUNSELING

Motivational Interviewing

IMMUNIZATIONS

SCREENING GUIDELINES FOR ADULTS

Screening for Unhealthy Weight and Diabetes Mellitus

Screening for Substance Use Disorders, Including Misuse of Prescription and Illicit Drugs

Screening for IPV, Domestic Violence, Elder Abuse, and Abuse of Vulnerable Adults

COUNSELING GUIDELINES FOR ADULTS

Weight Loss

Healthful Diet and Physical Activity

SCREENING AND COUNSELING GUIDELINES FOR ADULTS

Unhealthy Alcohol Use

Tobacco Use

Screening and Counseling for STIs

IMMUNIZATION GUIDELINES FOR ADULTS

Influenza Vaccine

Pneumococcal Vaccine

Varicella Vaccine

Herpes Zoster Vaccine

Tetanus, Diphtheria, Pertussis Vaccine

Human Papillomavirus Vaccine

Hepatitis A Vaccine

Hepatitis B Vaccine

PREVENTIVE CARE IN SPECIAL POPULATIONS

DISEASE-SPECIFIC RECOMMENDATIONS

REFERENCES

CHAPTER 7

Evaluating Clinical Evidence

USING ELEMENTS OF THE HISTORY AND PHYSICAL EXAMINATION AS DIAGNOSTIC TESTS

EVALUATING DIAGNOSTIC TESTS

Validity

APPLYING CONCEPTS TO SCREENING TESTS

Fagan Nomogram

Natural Frequencies

Reproducibility

CRITICALLY APPRAISING THE CLINICAL EVIDENCE

COMMUNICATING CLINICAL EVIDENCE TO PATIENTS

REFERENCES

UNIT 2

Regional Examinations

CHAPTER 8

General Survey, Vital Signs, and Pain

HEALTH HISTORY: GENERAL APPROACH

Fatigue and Weakness

Fever, Chills, and Night Sweats

Weight Change

Pain

PHYSICAL EXAMINATION: GENERAL APPROACH

TECHNIQUES OF EXAMINATION

General Survey

Vital Signs

Acute and Chronic Pain

Types of Pain

Assessing Acute and Chronic Pain

RECORDING YOUR FINDINGS

HEALTH PROMOTION AND COUNSELING: EVIDENCE AND RECOMMENDATIONS

Screening for Hypertension

Blood Pressure and Dietary Sodium

REFERENCES

CHAPTER 9

Cognition, Behavior, and Mental Status

ANATOMY AND PHYSIOLOGY

HEALTH HISTORY: GENERAL APPROACH

Anxiety, Excessive Worrying

Depressed Mood

Memory Problems

Patients with Medically Unexplained Symptoms

PHYSICAL EXAMINATION: GENERAL APPROACH

TECHNIQUES OF EXAMINATION

Appearance and Behavior

Speech and Language

Mood

Thought

Perceptions

Cognitive Functions

Higher Cognitive Functions

RECORDING YOUR FINDINGS

HEALTH PROMOTION AND COUNSELING: EVIDENCE AND RECOMMENDATIONS

Screening for Depression

Assessing for Suicide Risk

Screening for Neurocognitive Disorders

Screening for Substance Use Disorders, Including Misuse of Alcohol and Prescription and Illicit Drugs

REFERENCES

CHAPTER 10

Skin, Hair, and Nails

ANATOMY AND PHYSIOLOGY

Skin

Hair

Nails

Pilosebaceous Glands and Sweat Glands

HEALTH HISTORY: GENERAL APPROACH

Lesions

Rashes and Itching (Pruritus)

Hair Loss and Nail Changes

DESCRIBING SKIN LESIONS

Primary Lesion

Size

Number

Distribution

Configuration

Texture

Color

PHYSICAL EXAMINATION: GENERAL APPROACH

Lighting, Equipment, and Dermoscopy

Patient Gown

Handwashing

TECHNIQUES OF EXAMINATION

Standard Technique: Patient Position—Seated Then Standing

Alternative Technique: Patient Position—Supine Then Prone

Integrated Skin Examinations

SPECIAL TECHNIQUES

Patient Instructions for the Skin Self-Examination

Examining the Patient with Hair Loss

Evaluating the Bedbound Patient

RECORDING YOUR FINDINGS

HEALTH PROMOTION AND COUNSELING: EVIDENCE AND RECOMMENDATIONS

Epidemiology

Skin Cancer Prevention

Skin Cancer Screening

Screening for Melanoma: The ABCDEs

REFERENCES

CHAPTER 11

Head and Neck

ANATOMY AND PHYSIOLOGY

Head

Neck

HEALTH HISTORY: GENERAL APPROACH

Neck Mass or Lump

Thyroid Mass, Nodule, or Goiter

PHYSICAL EXAMINATION: GENERAL APPROACH

TECHNIQUES OF EXAMINATION

Hair

Scalp

Skull

Face

Skin

Cervical Lymph Nodes

Trachea

Thyroid Gland
Carotid Arteries and Jugular Veins

RECORDING YOUR FINDINGS

HEALTH PROMOTION AND COUNSELING: EVIDENCE AND RECOMMENDATIONS

Screening for Thyroid Dysfunction
Screening for Thyroid Cancer

REFERENCES

CHAPTER 12

Eyes

ANATOMY AND PHYSIOLOGY

Visual Fields
Visual Pathways
Autonomic Nerve Supply to the Eyes
Extraocular Movements

HEALTH HISTORY: GENERAL APPROACH

Vision Changes
Eye Pain, Redness, or Tearing
Double Vision

PHYSICAL EXAMINATION: GENERAL APPROACH

TECHNIQUES OF EXAMINATION

Visual Acuity
Visual Fields
Color Vision
Contrast Sensitivity
Eye Position and Alignment
Eyebrows
Eyelids
Lacrimal Apparatus
Conjunctiva and Sclera
Cornea and Lens
Iris
Pupils
Extraocular Muscles
Ophthalmoscopic (Funduscopy) Examination

SPECIAL TECHNIQUES

Eye Protrusion (Proptosis or Exophthalmos)
Nasolacrimal Duct Obstruction
Everting Upper Eyelid to Search for Foreign Body
Swinging Flashlight Test

RECORDING YOUR FINDINGS

HEALTH PROMOTION AND COUNSELING: EVIDENCE AND RECOMMENDATIONS

Visual Impairment

Screening for Glaucoma

UV-Related Eye Injuries

REFERENCES

CHAPTER 13

Ears and Nose

ANATOMY AND PHYSIOLOGY

Ear

Nose and Paranasal Sinuses

HEALTH HISTORY: GENERAL APPROACH

Hearing Loss

Earache and Ear Discharge

Tinnitus

Dizziness and Vertigo

Rhinorrhea and Nasal Congestion

Epistaxis

PHYSICAL EXAMINATION: GENERAL APPROACH

TECHNIQUES OF EXAMINATION

Auricle

Ear Canal and Tympanic Membrane

Testing Auditory Acuity or Gross Hearing

Testing for Conductive versus Sensorineural Hearing Loss: Tuning Fork Tests

Surface of the Nose

Nasal Cavity and Mucosa

Nasal Septum

Paranasal Sinuses

RECORDING YOUR FINDINGS

HEALTH PROMOTION AND COUNSELING: EVIDENCE AND RECOMMENDATIONS

SCREENING FOR HEARING LOSS

REFERENCES

CHAPTER 14

Throat and Oral Cavity

ANATOMY AND PHYSIOLOGY

Mouth, Gingiva, and Teeth

Tongue
Pharynx

HEALTH HISTORY: GENERAL APPROACH

Sore Throat
Bleeding or Swollen Gums
Hoarseness
Malodorous Breath

PHYSICAL EXAMINATION: GENERAL APPROACH

TECHNIQUES OF EXAMINATION

Lips and Oral Mucosa
Gums and Teeth
Roof and Floor of the Mouth and the Tongue
Pharynx

RECORDING YOUR FINDINGS

HEALTH PROMOTION AND COUNSELING: EVIDENCE AND RECOMMENDATIONS

Oral Health
Oral and Pharyngeal Cancer

REFERENCES

CHAPTER 15

Thorax and Lungs

ANATOMY AND PHYSIOLOGY

Locating Findings on the Chest
Breathing

HEALTH HISTORY: GENERAL APPROACH

Shortness of Breath (Dyspnea) and Wheezing
Cough
Hemoptysis
Chest Pain
Daytime Sleepiness, Snoring and Disordered Sleep

PHYSICAL EXAMINATION: GENERAL APPROACH

TECHNIQUES OF EXAMINATION

Initial Survey of Respiration and the Thorax
Posterior Chest
Anterior Chest

SPECIAL TECHNIQUES

Clinical Assessment of Pulmonary Function
Forced Expiratory Time
Identification of a Fractured Rib

RECORDING YOUR FINDINGS

HEALTH PROMOTION AND COUNSELING: EVIDENCE AND RECOMMENDATIONS

Lung Cancer

Latent Tuberculosis

Obstructive Sleep Apnea

REFERENCES

CHAPTER 16

Cardiovascular System

ANATOMY AND PHYSIOLOGY

Surface Projections of the Heart and Great Vessels

Cardiac Chambers, Valves, and Circulation

Events in the Cardiac Cycle

Splitting of Heart Sounds

Heart Murmurs

Relation of Auscultatory Findings to the Chest Wall

Conduction System

The Heart as a Pump

Arterial Pulses and Blood Pressure

Jugular Venous Pressure and Pulsations

Changes Over the Life Span

HEALTH HISTORY: GENERAL APPROACH

Chest Pain

Palpitations

Shortness of Breath

Swelling (Edema)

Fainting (Syncope)

PHYSICAL EXAMINATION: GENERAL APPROACH

TECHNIQUES OF EXAMINATION

Blood Pressure and Heart Rate

Jugular Venous Pressure

Carotid Arteries

Heart

SPECIAL TECHNIQUES: BEDSIDE MANEUVERS TO IDENTIFY MURMURS AND HEART FAILURE

Standing and Squatting

Valsalva Maneuver

Isometric Handgrip

Transient Arterial Occlusion

RECORDING YOUR FINDINGS

HEALTH PROMOTION AND COUNSELING: EVIDENCE AND RECOMMENDATIONS

Challenges of Cardiovascular Disease Prevention

Health Disparities in Cardiovascular Disease
Screening for Cardiovascular Risk Factors
Promoting Lifestyle Change and Risk Factor Modification

REFERENCES

CHAPTER 17

Peripheral Vascular System

ANATOMY AND PHYSIOLOGY

Arterial System
Venous System
Lymphatic System
Transcapillary Fluid Exchange

HEALTH HISTORY: GENERAL APPROACH

Peripheral Arterial Disease
Peripheral Venous Disease (or Venous Thromboembolism)

PHYSICAL EXAMINATION: GENERAL APPROACH

TECHNIQUES OF EXAMINATION

Arms
Abdomen
Legs

SPECIAL TECHNIQUES

Assessing for Peripheral Arterial Disease
Evaluating Arterial Perfusion of the Hand

RECORDING YOUR FINDINGS

HEALTH PROMOTION AND COUNSELING: EVIDENCE AND RECOMMENDATIONS

Screening for Lower Extremity Peripheral Artery Disease
Screening for Abdominal Aortic Aneurysm

REFERENCES

CHAPTER 18

Breasts and Axillae

ANATOMY AND PHYSIOLOGY

Female Breast
Axilla
Male Breast

HEALTH HISTORY: GENERAL APPROACH

Breast Lump or Mass
Breast Discomfort or Pain

Nipple Discharge

PHYSICAL EXAMINATION: GENERAL APPROACH

TECHNIQUES OF EXAMINATION

Female Breast

Axillae

Male Breast

SPECIAL TECHNIQUES

Examination after Mastectomy or Breast Reconstruction

RECORDING YOUR FINDINGS

HEALTH PROMOTION AND COUNSELING: EVIDENCE AND RECOMMENDATIONS

Breast Cancer in Women

MALE BREAST CANCER

REFERENCES

CHAPTER 19

Abdomen

ANATOMY AND PHYSIOLOGY

Abdominal Cavity and Contents

Pelvic Cavity and Contents

HEALTH HISTORY: GENERAL APPROACH

Abdominal Pain

Abdominal Pain and Associated Gastrointestinal Symptoms

Difficulty Swallowing (Dysphagia) and/or Painful Swallowing (Odynophagia)

Change in Bowel Function

Diarrhea

Constipation

Jaundice

Urinary Symptoms

Flank Pain and Ureteral Colic

PHYSICAL EXAMINATION: GENERAL APPROACH

TECHNIQUES OF EXAMINATION

Abdomen

Liver

Spleen

Kidneys

Urinary Bladder

Aorta

SPECIAL TECHNIQUES

Assessing Possible Ascites

Assessing Possible Appendicitis

Assessing Possible Acute Cholecystitis
Assessing Ventral Hernias
Abdominal Wall Mass

RECORDING YOUR FINDINGS

HEALTH PROMOTION AND COUNSELING: EVIDENCE AND RECOMMENDATIONS

Viral Hepatitis
Colorectal Cancer

REFERENCES

CHAPTER 20

Male Genitalia

ANATOMY AND PHYSIOLOGY

Genitalia
Groin
Lymphatics
Male Sexual Development and Function

HEALTH HISTORY: GENERAL APPROACH

Penile Discharge or Lesions and Scrotal or Testicular Pain, Swelling, or Lesions
Sexually Transmitted Infections

PHYSICAL EXAMINATION: GENERAL APPROACH

TECHNIQUES OF EXAMINATION

Penis
Scrotum and Scrotal Contents

SPECIAL TECHNIQUES

Evaluating Groin Hernias
Testicular Self-Examination

RECORDING YOUR FINDINGS

HEALTH PROMOTION AND COUNSELING: EVIDENCE AND RECOMMENDATIONS

Testicular Cancer

REFERENCES

CHAPTER 21

Female Genitalia

ANATOMY AND PHYSIOLOGY

Vulva
Vagina
Uterus
Adnexa

Pelvic Floor

Lymphatics

HEALTH HISTORY: GENERAL APPROACH

Menarche and Menses

Abnormal Bleeding

Menopause

Pelvic Pain—Acute and Chronic

Vulvovaginal Symptoms

PHYSICAL EXAMINATION: GENERAL APPROACH

Positioning

Examining Equipment

TECHNIQUES OF EXAMINATION

External Examination

Internal Examination

Hernias

SPECIAL TECHNIQUES

Assessing Urethritis

RECORDING YOUR FINDINGS

HEALTH PROMOTION AND COUNSELING: EVIDENCE AND RECOMMENDATIONS

Cervical Cancer

Menopause and Hormone Replacement Therapy

Ovarian Cancer

REFERENCES

CHAPTER 22

Anus, Rectum, and Prostate

ANATOMY AND PHYSIOLOGY

HEALTH HISTORY: GENERAL APPROACH

Change in Bowel Habits

Pain on Defecation

Anal Warts and Fissures

Weak Urinary Stream

PHYSICAL EXAMINATION: GENERAL APPROACH

TECHNIQUES OF EXAMINATION

Patient with a Prostate

Patient without a Prostate (Woman or Man with Prostatectomy)

RECORDING YOUR FINDINGS

HEALTH PROMOTION AND COUNSELING: EVIDENCE AND RECOMMENDATIONS

Prostate Cancer

REFERENCES

CHAPTER 23

Musculoskeletal System

ANATOMY AND PHYSIOLOGY

Joints

Bursae

Articular and Extraarticular Joint Structures

HEALTH HISTORY: GENERAL APPROACH

Joint Pain

Neck Pain

Low Back Pain

PHYSICAL EXAMINATION: GENERAL APPROACH

Inspection

Palpation

Range of Motion

Special Maneuvers

Other Examination Techniques

REGIONAL JOINT EXAMINATIONS

Temporomandibular Joint

Shoulder Joint

Elbow Joint

Wrist and Hand Joints

Vertebral Spine

Hip Joint

Knee Joint

Special Techniques: Tests for Knee Joint Effusions

Ankle Joint and Foot

SPECIAL TECHNIQUES

Measuring Leg Length

Describing Limited Joint Motion

RECORDING YOUR FINDINGS

HEALTH PROMOTION AND COUNSELING: EVIDENCE AND RECOMMENDATIONS

Low Back Pain

Osteoporosis

Preventing Falls

REFERENCES

CHAPTER 24

Nervous System

ANATOMY AND PHYSIOLOGY

Central Nervous System
Peripheral Nervous System
Motor Pathways
Sensory Pathways
Spinal Reflexes: Muscle Stretch Response

HEALTH HISTORY: GENERAL APPROACH

Headache
Dizziness or Lightheadedness
Weakness
Numbness or Abnormal or Absent Sensation
Fainting and Blacking Out (Near-Syncope and Syncope)
Seizures
Tremors or Involuntary Movements

PHYSICAL EXAMINATION: GENERAL APPROACH

TECHNIQUES OF EXAMINATION

Cranial Nerves
Motor System
Sensory System
Muscle Stretch Reflexes
Cutaneous or Superficial Stimulation Reflexes

SPECIAL TECHNIQUES

Meningeal Signs
Lumbosacral Radiculopathy: Straight-Leg Raise
Asterixis (Flapping Tremor)
Assessing the Comatose Patient

RECORDING YOUR FINDINGS

HEALTH PROMOTION AND COUNSELING: EVIDENCE AND RECOMMENDATIONS

Preventing Cerebrovascular Disease
Screening for Asymptomatic Carotid Artery Stenosis
Screening for Diabetic Peripheral Neuropathy

REFERENCES

UNIT 3

Special Populations

CHAPTER 25

Children: Infancy through Adolescence

GENERAL PRINCIPLES OF CHILD DEVELOPMENT

SURVEILLANCE OF DEVELOPMENT

- Physical Development
- Cognitive Development
- Language Development
- Social and Emotional Development
- Developmental Quotient

KEY COMPONENTS OF HEALTH PROMOTION

NEWBORNS AND INFANTS

HEALTH HISTORY: GENERAL APPROACH

SURVEILLANCE OF DEVELOPMENT

- Physical Development
- Cognitive and Language Development
- Social and Emotional Development

PHYSICAL EXAMINATION: GENERAL APPROACH

- Newborns
- Infants

TECHNIQUES OF EXAMINATION: INFANTS

- Assessment at Birth

RECORDING YOUR FINDINGS

HEALTH PROMOTION AND COUNSELING: EVIDENCE AND RECOMMENDATIONS

PRESCHOOL AND SCHOOL-AGED CHILDREN—HEALTH HISTORY: GENERAL APPROACH

- Establishing Rapport
- Working with Families
- Multiple Agendas
- Family as a Resource
- Hidden Agendas

SURVEILLANCE OF DEVELOPMENT: EARLY CHILDHOOD: 1 TO 4 YEARS

- Physical Development
- Cognitive and Language Development

SURVEILLANCE OF DEVELOPMENT: MIDDLE CHILDHOOD, 5 TO 10 YEARS

- Physical Development
- Cognitive and Language Development
- Social and Emotional Development

PHYSICAL EXAMINATION: GENERAL APPROACH

- Assessing Younger Children
- Assessing Older Children

TECHNIQUES OF EXAMINATION

Somatic Growth

Vital Signs

Skin

Head

Eyes

Ears

Nose and Sinuses

Mouth and Pharynx

Thorax and Lungs

Heart

Abdomen

Female Genitalia

Rectum and Anus

Musculoskeletal System

Nervous System

RECORDING YOUR FINDINGS

HEALTH PROMOTION AND COUNSELING: EVIDENCE AND RECOMMENDATIONS

Children 1 to 4 Years

Children 5 to 10 Years

ADOLESCENTS: HEALTH HISTORY

HEEADSSS Assessment

SURVEILLANCE OF DEVELOPMENT: 11 TO 20 YEARS

Physical Development

Cognitive Development

Social and Emotional Development

Gender and Sexual Identity Formation among Adolescents

PHYSICAL EXAMINATION: GENERAL APPROACH

TECHNIQUES OF EXAMINATION

Somatic Growth: Height and Weight

Vital Signs

Skin

Head, Eyes, Ears, Nose, Mouth, and Neck

Thorax and Lungs

Breasts

Heart

Abdomen

Male Genitalia

Female Genitalia

Rectum and Anus

Musculoskeletal System

Nervous System

RECORDING YOUR FINDINGS

HEALTH PROMOTION AND COUNSELING: EVIDENCE AND RECOMMENDATIONS

REFERENCES

CHAPTER 26

Pregnant Woman

ANATOMY AND PHYSIOLOGY

Physiologic Hormonal Changes

Anatomic Changes

HEALTH HISTORY: GENERAL APPROACH

Initial Prenatal History

Subsequent Prenatal Visits

PHYSICAL EXAMINATION: GENERAL APPROACH

TECHNIQUES OF EXAMINATION

Positioning

Examining Equipment

General Inspection

Height, Weight, and Vital Signs

Head and Neck

Thorax and Lungs

Heart

Breasts

Abdomen

Genitalia

Anus, Rectum, and Rectovaginal Septum

Extremities

SPECIAL TECHNIQUES

Leopold Maneuvers

RECORDING YOUR FINDINGS

HEALTH PROMOTION AND COUNSELING: EVIDENCE AND RECOMMENDATIONS

Nutrition

Weight Gain

Exercise and Physical Activity

Substance Use including Tobacco, Alcohol, and Illicit Drugs

Intimate Partner Violence Screening

Screening for Perinatal Depression

Immunizations

Prenatal Laboratory Screenings

Genetic Testing and Aneuploidy Screening

Prenatal Supplementation

Unintended Pregnancy

REFERENCES

CHAPTER 27

Older Adult

ANATOMY AND PHYSIOLOGY

Vital Signs

Skin, Nails, and Hair

Eyes

Ears

Nose, Mouth, Teeth, and Lymph Nodes

Thorax and Lungs

Cardiovascular System

Peripheral Vascular System

Breasts and Axillae

Abdomen

Male and Female Genitourinary System; Prostate

Musculoskeletal System

Nervous System

HEALTH HISTORY: GENERAL APPROACH

Communicating Effectively with Older Adults

Shaping the Content and Pace of the Visit

Eliciting Symptoms from the Older Adult

Addressing Cultural Dimensions of Aging

Functional Impairments in Activities of Daily Living and Instrumental Activities of Daily Living

Medication Management

Smoking

Alcohol

Nutrition

SPECIAL TOPICS IN OLDER ADULT CARE

Frailty

Advance Directives and Palliative Care

PHYSICAL EXAMINATION: GENERAL APPROACH

TECHNIQUES OF EXAMINATION

Assessing Functional Status

General Survey

Vital Signs

Skin, Hair, and Nails

Eyes

Ears

Mouth and Teeth

Neck

Thorax and Lungs
Cardiovascular System
Breasts and Axillae
Peripheral Vascular System
Abdomen
Female Genitalia and Pelvic Examination
Male Genitalia and Prostate
Musculoskeletal System
Nervous System

RECORDING YOUR FINDINGS

HEALTH PROMOTION AND COUNSELING: EVIDENCE AND RECOMMENDATIONS

When to Screen
Screening for Visual and Hearing Impairments
Exercise and Physical Activity
Household Safety and Fall Prevention
Immunizations
Cancer Screening
Detecting the “3 Ds”: Delirium, Dementia, and Depression
Elder Mistreatment and Abuse

REFERENCES

Index

List of Tables

CHAPTER 1 Approach to the Clinical Encounter

Table 1-1: Example of a Comprehensive Clinical Record: The Case of Patient MN

CHAPTER 2 Interviewing, Communication, and Interpersonal Skills

Table 2-1: Motivational Interviewing: A Clinical Example

Table 2-2: SBAR: A Tool for Interprofessional Communication

CHAPTER 3 Health History

Table 3-1: Suggested Templates for Documenting the History of Present Illness

CHAPTER 5 Clinical Reasoning, Assessment, and Plan

Table 5-1: Example of a Progress Note: The Case of Patient MN: Follow-Up Clinic Visit 1 Mo Later

CHAPTER 8 General Survey, Vital Signs, and Pain

Table 8-1: Patients with Hypertension: Recommended Changes in Diet

CHAPTER 9 Cognition, Behavior, and Mental Status

Table 9-1: Central Nervous System Structures and Mental Disorders

Table 9-2: Neurocircuitry of Mental Disorders

Table 9-3: Neurocognitive Disorders: Delirium and Dementia

Table 9-4: Somatic Symptom and Related Disorders

Table 9-5: Screening for Depression: The Geriatric Depression Scale (Short Form)

Table 9-6: Screening for Depression: The Patient Health Questionnaire (PHQ-9)

Table 9-7: Screening for Dementia: The Mini-Cog

Table 9-8: Screening for Dementia: The Montreal Cognitive Assessment (MoCA)

CHAPTER 10 Skin, Hair, and Nails

Table 10-1: Describing Primary Skin Lesions: Flat, Raised, and Fluid-Filled

Table 10-2: Additional Primary Lesions: Pustules, Furuncles, Nodules, Cysts, Wheals, Burrows

Table 10-3: Dermatology Safari: Benign Lesions

Table 10-4: Rough Lesions: Actinic Keratoses, Squamous Cell Carcinoma, and Their Mimics

Table 10-5: Pink Lesions: Basal Cell Carcinoma and Its Mimics

Table 10-6: Brown Lesions: Melanoma and Its Mimics

Table 10-7: Vascular and Purpuric Lesions of the Skin

Table 10-8: Hair Loss

Table 10-9: Findings in or Near the Nails

Table 10-10: Systemic Diseases and Associated Skin Findings

Table 10-11: Acne Vulgaris—Primary and Secondary Lesions

Table 10-12: Signs of Sun Damage

Table 10-13: Pressure Injuries

CHAPTER 11 Head and Neck

Table 11-1: Symptoms and Signs of Thyroid Dysfunction

Table 11-2: Selected Facies

Table 11-3: Thyroid Enlargement and Function

CHAPTER 12 Eyes

Table 12-1: Red Eyes

Table 12-2: Visual Field Defects

Table 12-3: Variations and Abnormalities of the Eyelids

Table 12-4: Lumps and Swellings in and Around the Eyes

Table 12-5: Opacities of the Cornea and Lens

Table 12-6: Pupillary Abnormalities

Table 12-7: Dysconjugate Gaze

Table 12-8: Normal Variations of the Optic Disc

Table 12-9: Abnormalities of the Optic Disc

Table 12-10: Retinal Arteries and Arteriovenous Crossings: Normal and Hypertensive

Table 12-11: Red Spots and Streaks in the Fundi

Table 12-12: Light-Colored Spots in the Fundi

CHAPTER 13 Ears and Nose

Table 13-1: Dizziness and Vertigo

Table 13-2: Lumps on or Near the Ear

Table 13-3: Abnormalities of the Tympanic Membrane

Table 13-4: Patterns of Hearing Loss

CHAPTER 14 Throat and Oral Cavity

- Table 14-1: Abnormalities of the Lips
- Table 14-2: Findings in the Pharynx, Palate, and Oral Mucosa
- Table 14-3: Findings in the Gums and Teeth
- Table 14-4: Findings in or under the Tongue

CHAPTER 15 Thorax and Lungs

- Table 15-1: Dyspnea
- Table 15-2: Cough and Hemoptysis
- Table 15-3: Chest Pain
- Table 15-4: Abnormalities in Rate and Rhythm of Breathing
- Table 15-5: Deformities of the Thorax
- Table 15-6: Normal and Altered Breath and Voice Sounds
- Table 15-7: Adventitious (Added) Lung Sounds: Causes and Qualities
- Table 15-8: Physical Findings in Selected Chest Disorders

CHAPTER 16 Cardiovascular System

- Table 16-1: Selected Heart Rates and Rhythms
- Table 16-2: Selected Irregular Rhythms
- Table 16-3: Syncope and Similar Disorders
- Table 16-4: Abnormalities of the Arterial Pulse and Pressure Waves
- Table 16-5: Variations and Abnormalities of the Ventricular Impulses
- Table 16-6: Variations in the First Heart Sound—S₁
- Table 16-7: Variations in the Second Heart Sound—S₂
- Table 16-8: Extra Heart Sounds in Systole
- Table 16-9: Extra Heart Sounds in Diastole
- Table 16-10: Midsystolic Murmurs

Table 16-11: Pansystolic (Holosystolic) Murmurs

Table 16-12: Diastolic Murmurs

Table 16-13: Cardiovascular Sounds with Both Systolic and Diastolic Components

CHAPTER 17 Peripheral Vascular System

Table 17-1: Types of Peripheral Edema

Table 17-2: Painful Peripheral Vascular Disorders and Their Mimics

Table 17-3: Chronic Insufficiency of Arteries and Veins

Table 17-4: Common Ulcers of the Ankles and Feet

CHAPTER 18 Breasts and Axillae

Table 18-1: Common Breast Masses

Table 18-2: Visible Signs of Breast Cancer

CHAPTER 19 Abdomen

Table 19-1: Abdominal Pain

Table 19-2: Dysphagia

Table 19-3: Diarrhea

Table 19-4: Constipation

Table 19-5: Black and Bloody Stool

Table 19-6: Urinary Frequency, Nocturia, and Polyuria

Table 19-7: Urinary Incontinence

Table 19-8: Localized Bulges in the Abdominal Wall

Table 19-9: Protuberant Abdomens

Table 19-10: Sounds in the Abdomen

Table 19-11: Tender Abdomens

Table 19-12: Liver Enlargement: Apparent and Real

CHAPTER 20 Male Genitalia

Table 20-1: Sexually Transmitted Infections of the Male Genitalia

Table 20-2: Abnormalities of the Penis and Scrotum

Table 20-3: Abnormalities of the Testis

Table 20-4: Abnormalities of the Epididymis and Spermatic Cord

Table 20-5: Course, Presentation, and Differentiation of Hernias in the Groin

CHAPTER 21 Female Genitalia

Table 21-1: Lesions of the Vulva

Table 21-2: Bulges and Swelling of the Vulva, Vagina, and Urethra

Table 21-3: Vaginal Discharge

Table 21-4: Variations in the Cervical Surface

Table 21-5: Shapes of the Cervical Os

Table 21-6: Abnormalities of the Cervix

Table 21-7: Positions of the Uterus

Table 21-8: Abnormalities of the Uterus

Table 21-9: Adnexal Masses

CHAPTER 22 Anus, Rectum, and Prostate

Table 22-1: BPH Symptom Score: American Urological Association

Table 22-2: Abnormalities of the Anus, Surrounding Skin, and Rectum

Table 22-3: Abnormalities of the Prostate

CHAPTER 23 Musculoskeletal System

Table 23-1: Patterns of Pain in and Around the Joints

Table 23-2: Systemic Manifestations of Musculoskeletal Disorders

Table 23-3: Pains in the Neck

Table 23-4: Low Back Pain

- Table 23-5: Painful Shoulders
- Table 23-6: Swollen or Tender Elbows
- Table 23-7: Arthritis in the Hands
- Table 23-8: Swellings and Deformities of the Hands
- Table 23-9: Tendon Sheath, Palmar Space, and Finger Infections
- Table 23-10: Abnormalities of the Feet
- Table 23-11: Abnormalities of the Toes and Soles

CHAPTER 24 Nervous System

- Table 24-1: Disorders of the Central and Peripheral Nervous Systems
- Table 24-2: Disorders of Speech
- Table 24-3: Abnormalities of Gait and Posture
- Table 24-4: Primary Headaches
- Table 24-5: Secondary Headaches and Cranial Neuralgias
- Table 24-6: Types of Stroke
- Table 24-7: Seizure Disorders
- Table 24-8: Tremors and Involuntary Movements
- Table 24-9: Nystagmus
- Table 24-10: Types of Facial Paralysis
- Table 24-11: Abnormal Body Postures
- Table 24-12: Disorders of Muscle Tone
- Table 24-13: Glasgow Coma Scale
- Table 24-14: Metabolic and Structural Coma
- Table 24-15: Pupils in Comatose Patients

CHAPTER 25 Children: Infancy through Adolescence

- Table 25-1: Abnormalities in Heart Rhythm and Blood Pressure
- Table 25-2: Common Skin Rashes and Skin Findings in Newborns and Infants

Table 25-3: Warts, Lesions That Resemble Warts, and Other Raised Lesions

Table 25-4: Common Skin Lesions during Childhood

Table 25-5: Abnormalities of the Head

Table 25-6: Diagnostic Facies in Infancy and Childhood

Table 25-7: Abnormalities of the Eyes, Ears, and Mouth

Table 25-8: Abnormal Infant Cries (If Persistent)

Table 25-9: Abnormalities of the Teeth, Pharynx, and Neck

Table 25-10: Cyanosis in Children

Table 25-11: Congenital Heart Murmurs

Table 25-12: Physical Signs of Sexual Abuse

Table 25-13: Common Abnormalities in the Male Genitourinary System

Table 25-14: Common Musculoskeletal Findings in Young Children

Table 25-15: Power of Prevention: Vaccine-Preventable Diseases

CHAPTER 26 Pregnant Woman

Table 26-1: Anatomic and Physiologic Changes in Normal Pregnancy

CHAPTER 27 Older Adult

Table 27-1: Selected Normal Anatomic and Physiologic Changes with Aging and Related Disease Outcomes

Table 27-2: Interviewing Older Adults: Enhancing Culturally Appropriate Care

UNIT 1

Foundations of Health Assessment

CHAPTER 1

Approach to the Clinical Encounter

The Bates' suite offers these additional resources to enhance learning and facilitate understanding of this chapter:

- *Bates' Pocket Guide to Physical Examination and History Taking*, 9th edition
- *Bates' Visual Guide to Physical Examination*
- thePoint online resources, for students and instructors:
<http://thepoint.lww.com>

“The ritual of one individual coming to another and telling him things that she would not tell her preacher or rabbi; and then, incredibly, on top of that, disrobing and allowing touch...I think our skills in examining a patient have to be worthy of that kind of trust.”

~Abraham Verghese, MD, A Doctor's Touch, TEDGlobal, 2011.

FOUNDATIONAL SKILLS ESSENTIAL TO THE CLINICAL ENCOUNTER

As you embark on clinical training, you will acquire a growing array of time-honored skills that deepen your patient relationships and acumen in patient care. A *clinical skill* is any discrete act within the overall process of patient care.¹ Clinical skills are the singular elements that constitute clinical competence. The purposeful selection and integration of this set of individual skillful acts during the patient encounter lay the foundation for clinical care. These skills evolve with each patient as you develop your professional

relationship, take the clinical history, perform a mental and physical examination, initiate clinical tests or procedures, and undertake diagnostic and therapeutic interventions.

The acquisition and effective implementation of clinical skills is fundamentally developmental in nature and grows over time.² To become a skilled clinician, you need to integrate contemporary biomedicine in a professional manner into the care of your patients within their personal, cultural, and social life context. As a student, you acquire these clinical skills as you move to active patient assessment, gradually at first, but then with growing confidence and expertise, and ultimately clinical competence. In doing so, you must commit to ongoing practice and honesty in self-assessment.²



FIGURE 1-1. Therapeutic alliance between clinician and patient.

The initial chapters in this unit will introduce you to the essentials of the clinical encounter, especially establishing trust—the foundation of your therapeutic alliance with patients (Fig. 1-1). At first, you will focus on gathering information, but with experience and empathic listening, you will allow the patient's story to unfold in its most authentic and detailed form. The initial chapters in this unit From mastery of these skills and the mutual trust and respect of caring patient relationships, emerge the timeless rewards of the clinical professions. These are the fundamental features of all clinical care.²

Chapter Content Guide

- Approach to the Clinical Encounter
- Approaches to Specific Patient Populations Including Persons with Physical and Sensory Disabilities and the Lesbian, Gay, Bisexual, Transgender and Queer/Questioning (LGBTQ) Population
- Disparities in Health Care
- Other Major Considerations
- Clinical Documentation including the Electronic Health Record

APPROACH TO THE CLINICAL ENCOUNTER

The approach to a clinical encounter is *both clinician-centered and patient-centered*. In the more symptom-focused *clinician-centered* approach, the clinician “takes charge of the interaction to meet his or her own need to acquire the symptoms, their details, and other data that will help him or her identify a disease,” which, if used exclusively, can often bypass the personal dimensions of the illness.^{3,4} This framework emphasizes the features of pathologic disease at the risk of understanding the highly individual needs and perspectives of each patient. As a consequence, information required to understand and manage patients’ problems may never be elicited.

In contrast, the *patient-centered* approach “recognizes the importance of patients’ expressions of personal concerns, feelings, and emotions” and evokes “the personal context of the patient’s symptoms and disease.”³ Experts have defined patient-centered interviewing as “following the patient’s lead to understand their thoughts, ideas, concerns and requests, without adding additional information from the clinician’s perspective.”³

The *disease/illness distinction model* helps elucidate these different yet complementary perspectives of the clinician and the patient.⁵ *Disease* is the explanation that the *clinician* uses to organize symptoms that leads to a clinical diagnosis. *Illness* is a construct that explains how the *patient*

experiences the disease, including its effects on relationships, function, and sense of well-being. Many factors may shape this experience, including prior personal or family health, its impact on everyday life, the patient's outlook, style of coping, and expectations about care. [The clinical interview needs to incorporate both the clinician's and the patient's views of reality, disease, and illness.](#)

For example, if you are seeing a patient with a sore throat, you may focus on specific points in the history that differentiate streptococcal pharyngitis from other etiologies, or on your patient's questionable history of allergy to penicillin. However, your patient may in fact be worried about pain and difficulty swallowing, missing time from work, or a cousin who had sore throat and was later diagnosed to have throat cancer. As you can see, even a straightforward symptom like sore throat can illustrate these divergent concerns.^{3,6} [Therefore an effective and skilled patient–clinician encounter merges both the patient-centered and clinician-centered approaches.](#)

Evidence suggests that integrating these approaches leads to a more complete picture of the patient's illness and allows clinicians to more fully convey the caring attributes of “respect, empathy, humility, and sensitivity.”^{3,7} Evidence also shows that this merged approach is not only more satisfying for the patient and the clinician, but also more effective in achieving desired health outcomes.^{8,9} Using both approaches in your clinical encounters results in looking at patients' problems from two perspectives: your own as well as theirs. [The balance between these two essential components results in an effective clinical interview in a patient encounter.](#)

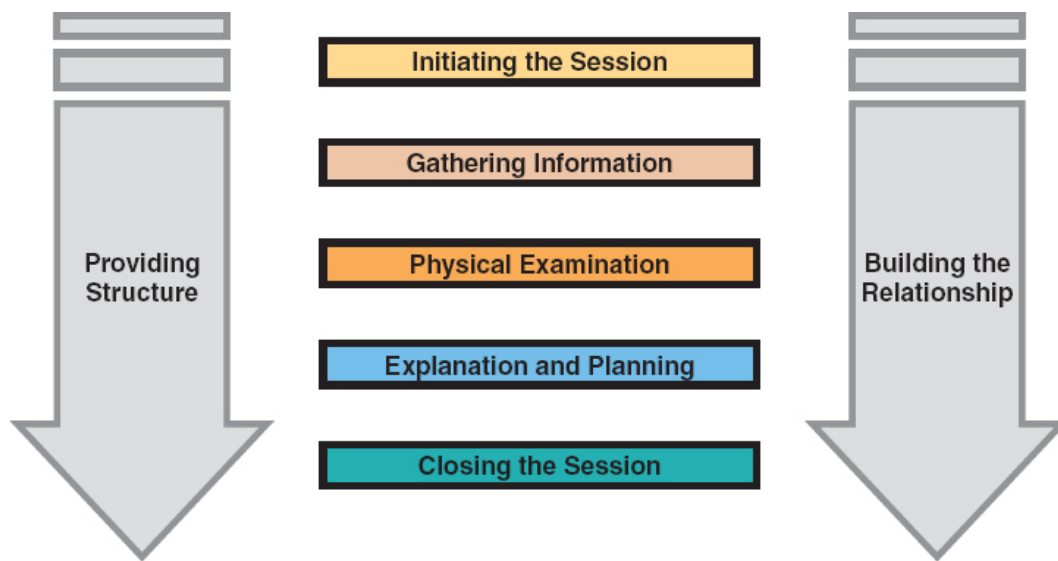

FIGURE 1-2. Enhanced Calgary–Cambridge Guides. Enhanced Calgary-Cambridge Guides: Structure and timeline of the clinical encounter. (Reproduced from Kurtz S et al. *Acad Med.* 2003;78(8):802–809.)

An illustrative example of this framework is the enhanced *Calgary–Cambridge Guides* (Fig. 1-2) which describe the structure and timeline of the clinical encounter and highlight the need to elicit information regarding both the biomedical disease process and the patient’s perspective. They also include a place for the physical examination. The structure includes five major steps: *initiating the session*, *information gathering*, *the physical examination*, *explaining and planning*, and *closing the session*.^{10–12}

STRUCTURE AND SEQUENCE OF THE CLINICAL ENCOUNTER

In general, an effective clinical encounter moves through a logical sequence (Box 1-1).¹³ In this chapter we focus on the behaviors related to the initiation and closure of the clinical encounter as well as the exploration of the patient’s perspectives of his or her illness. The succeeding chapters will focus on behaviors that explore the clinician’s perspective of disease including relevant patient background and context (Chapter 3, Health History), the physical examination (Chapter 4, Physical Examination and the regional chapters) and the explanation of the differential diagnosis and plan (Chapter 5, Clinical Reasoning, Assessment, and Plan). The wide variety of

verbal and nonverbal communication skills and general strategies which contribute to enhance your clinical encounters are detailed in [Chapter 2](#), Interviewing, Communication, and Interpersonal Skills.

Box 1-1. General Structure and Sequence of the Clinical Encounter

1. Initiating the encounter
 - Setting the stage/preparation
 - Greeting the patient and establishing initial rapport
2. Gathering information
 - Initiating information gathering
 - Exploring patient's perspective of illness
 - Exploring biomedical perspective of disease including relevant background and context
3. Performing the physical examination
4. Explaining and planning
 - Provide correct amount and type of information
 - Negotiate plan of action
 - Shared decision making
5. Closing the encounter

Note: Two additional frameworks occur as continuous threads throughout the sequence—namely, building the relationship and structuring the interview (see [Fig. 1-2](#)).

Source: Adapted from Kurtz S et al. *Acad Med*. 2003;78(8):802–809; van de Poel K et al. *Communication Skills for Foreign and Mobile Medical Professionals*. Springer; 2013:xvii, 145; de Haes et al. *Patient Educ Couns*. 2009;74:287–294.

Stage 1: Initiating the Encounter

This is the stage of relationship building with your patient. [Fostering the patient–clinician relationship is critical because without a good relationship none of the other goals of the clinical encounter can be pursued in an optimal manner.](#)¹⁴ Respect trust, and rapport are necessary components of a therapeutic relationship that is just beginning.

Set the Stage.

Prepare for the interview. Check your appearance. Make sure the patient is comfortable and the environment is conducive to the very personal information soon to be shared. You will find that each interview has its own rhythm and sequence. Master the steps described. Finally, the interview has

important societal dimensions. Reflect on any biases you have that color your reactions to the patient and the therapeutic alliance you need to create.

See discussion of bias in health care on pp. 19–20.

Adjust the Environment.

Make the interview setting as private and comfortable as possible. You may have to talk with the patient in surroundings like a two-bedded hospital room or the corridor of a busy emergency department. Making the environment as confidential as possible improves communication. If there are privacy curtains, try to pull them shut. Suggest moving to an empty room instead of talking in a waiting area. If possible, adjust the room temperature for the patient's comfort. *As the clinician, it is part of your role to make the patient more comfortable.* These efforts are always worth the time.



FIGURE 1-3. Move physical barriers out of the way and sit at eye level. (Used with permission from Shutterstock. By Monkey Business Images.)

Consider the best way to *arrange the room* and how close you should be to the patient. Remember that many factors may influence preferences about interpersonal space such as cultural background and individual taste. Choose a distance that facilitates conversation and allows good eye contact. You should probably be within several feet, close enough to hear and be heard clearly. Pull up a chair and, if possible, sit at eye level with the patient. Move physical barriers like bed railings or bedside tables out of the way (Fig. 1-3). In an outpatient setting, sitting on a rolling stool, for example, allows you to change distances in response to patient cues. Avoid arrangements that convey disrespect, like interviewing a woman already

positioned for a pelvic examination or talking through a bathroom door or with your back facing the patient while washing your hands. Position a computer monitor so as not to obstruct your view of the patient or hide your face from the patient. Also position the monitor so you can easily swivel its base if necessary, to show information on the screen such as a radiographic image or laboratory result value. Lighting also makes a difference. If you sit between a patient and a bright light or window the patient may have to squint to see you, lending the interaction an air of interrogation.



FIGURE 1-4. Review the health record before the clinical encounter. (Used with permission from Shutterstock. By wavebreakmedia.)

Review the Clinical Record.

Before seeing the patient, *review the clinical record* (Fig. 1-4). This provides important background information and suggests areas you need to explore. Review identifying data such as age, gender, address, and insurance. Look at the *Patient Problem List* and review the patient's medications and allergies. Even though the clinical record usually contains past diagnoses and treatments, you need to make your own assessment based on what you learn from the visit ahead. The clinical record is compiled from many observers. Data may be incomplete or even disagree with what the patient tells you. Reconciling these discrepancies in the record is important for the patient's care. Be prepared for problems that may arise from documentation mismatches, especially as electronic health records are in the process of being able to document and display preferred names and gender pronouns.

See Chapter 5, Clinical Reasoning, Assessment, and Plan, for discussion of the Patient Problem List, pp. 153–154.

See Chapter 2, Interviewing, Communication, and Interpersonal Skills, for discussion on integrating the electronic health record (EHR) in the patient-centered interview, pp. 68–69.

Set Your Agenda.

Before you talk with the patient, clarify your goals for the interview. As a student, your primary purpose may be to complete a comprehensive history required for your rotation. As an advanced trainee or practicing clinician, your goals can range from assessing a new concern, to treatment follow-up, to completing forms. *The clinician must balance these provider-centered goals with patient-centered goals.* Weighing multiple agendas arising from the needs of the patient, the patient’s family, and health care agencies and facilities. Taking a few minutes to think about your goals makes it easier to align your priorities with the patient’s agenda.¹⁵

Greet the Patient and Establish Initial Rapport.

The initial moments of your encounter lay the foundation for your ongoing relationship. How you greet the patient and other visitors in the room, provide for the patient’s comfort, and arrange the physical setting, all shape the patient’s first impressions (Fig. 1-5). Relating effectively with patients is among the most valued skills of clinical care. For the patient, “a feeling of connectedness ... of being deeply heard and understood ... is the very heart of healing.”¹⁶ For the clinician, this deeper relationship enriches the rewards of patient care.^{17–19}

As you begin, *welcome the patient by introducing yourself*, giving your own first and last name. If possible, shake hands with the patient. *If this is the first time you are seeing the patient, explain your role, your status as a student or trainee, and how you will be involved in their care.*



FIGURE 1-5. Greeting the patient and establishing rapport. (Used with permission from Shutterstock. By wavebreakmedia.)

Identify Patient Title, Name, and Preferred Gender Pronoun.

As much as possible, let the patient dictate how they would like to be addressed ([Box 1-2](#)). Clinicians should ask all patients their *preferred name* and *gender pronouns*, ideally at the beginning of the visit and/or on an intake questionnaire. This includes formal titles such as Mr., Mrs., Ms. or honorifics such as Professor or Doctor. This not only provides valuable information about the patient’s identity but is also important in establishing rapport and showing respect, especially if you are seeing the patient for the first time. This promotes a welcoming environment, especially those individuals whose preferred titles or names do not conform to societal norms.

Box 1-2. Obtaining Patients’ Preferred Method of Address

Example:

Student: “Good morning. I am Susannah Velasquez, a third-year clinical student. I am part of the clinical team taking care of you. I am here to assist them figure out how we can best help you. Are you Richard Clarkson?”

Patient: “Yes.”

Student: “How would you like me to address you?”

Patient: “You can call me Mr. Clarkson.” Or, “Richard is fine.”

The *preferred name* may be a nickname (e.g., “Bill” for “William”), use of a middle name, or some other name altogether. After stating your name, ask the patient what name they would like to be called. If you are unsure how to

pronounce the patient's name, don't be afraid to ask. You can say, *"I am afraid of mispronouncing your name. Could you say it for me?"* Then repeat it to make sure that you heard it correctly. For transgender and gender nonbinary patients, the preferred name may match their affirmed gender and also be recognizable as a different gender than the name assigned at birth.²⁰

Except with children or adolescents, avoid first names until you have specific permission. Calling a patient *"dear," "sweetie"* or overly familiar names can depersonalize and demean.²¹

The concept of gender is evolving, and therefore so are gender identities. All patients, regardless of gender identity, have *pronouns*. When asking patients about their pronouns, it can be helpful to share your own pronouns with patients, asking: *"Which gender pronouns do you use?"* (Box 1-3). For example, *"I use . . . he and him/she and hers/they and theirs."* Some of your patients may use nontraditional pronouns.

Box 1-3. Obtaining Patients' Gender Pronoun

Example:

Student: *"Good morning. I am Susannah Velasquez, a third-year clinical student. I am part of the clinical team taking care of you and will assist them figure out how we can best help you. Are you Richard Clarkson?"*

Patient: *"Yes."*

Student: *"How would you like me to address you?"*

Patient: *"You can call me Mr. Clarkson." Or, "Richard is fine."*

Student: *"It is a pleasure to meet you, Mr. Clarkson. Please call me Susie. May I ask you a few more background questions before we start?"*

Patient: *"Sure."*

Student: *"In our effort to promote an inclusive and respectful environment, we use pronouns that are right for us. The pronouns I prefer when others talk about me are 'she' and 'her.' How about you? What pronouns do you prefer?"*

Patient: *"I use 'he' and 'him', I guess."*

It is important to then use the title, name, and pronoun the patient has provided, both with the patient but also when talking about the patient to other clinicians and staff. Referring to a patient with the wrong name or pronoun, can make them feel disrespected, invalidated, dismissed, alienated, or dysphoric.

It is not always possible to avoid making mistakes and simple apologies can go a long way. If you do slip, you can say something like: *“I apologize for using the wrong pronoun or preferred name. I did not mean to disrespect you.”* It can be tempting to overstate how badly you feel about making a mistake, but that would only make the mis-gendered patient feel more awkward and inclined to comfort you, which is not appropriate.

Approach to Establishing Rapport with Specific Populations

Newborns and Infants. It is obvious that newborns (birth to 30 days) and infants (1 month to 1 year) will not be able to communicate like older children, but that does not mean that building rapport is any less important. Never forget that having a baby is a major milestone in many people’s lives; congratulate the family on the new baby if appropriate for the circumstances. Encourage the caregivers to feed the baby either while you are talking or before the encounter begins to help keep the baby calm and relaxed. This will also naturally lead into a good feeding history. Although newborns may not be able to talk with you, they will still react to the emotional and physical cues that you convey, so keep your voice calm. Encourage caregivers to hold the baby wherever they are most comfortable for as much of the encounter as possible. It is often helpful to begin a newborn or infant encounter by focusing on the caregivers and asking about their well-being. This makes it obvious that you are caring as much for them as their child and typically helps them feel at ease, while allowing you to introduce quick screening questions about family health topics.

See Chapter 25, *Children: Infancy through Adolescence*, for further discussion of newborns and infants, pp. 942–994.

Young and School-Aged Children. Young (1 to 4 years) and school-aged children (5 to 10 years) can be among the most challenging patients. The school-aged years are characterized by increasing feelings of autonomy, socialization, and curiosity, all things to which you as a clinician will need to be sensitive (Fig. 1-6). For a young child, you may come into a room and find your patient in a tantrum before you even begin. Distraction and mood management are essential; several institutions even go so far as to employ medical clowns.^{22,23} Beginning the encounter from a place of play is a great way to build rapport with the child and the parents. Luckily many of the important milestones to assess in this age group are typical ways of playing,

that is, jumping, drawing, imitation, and throwing a ball. Begin the encounter by introducing yourself to the patient first and then to the family. While the child is scribbling, playing with a stuffed animal or drawing, take this opportunity to obtain the health history from the caregiver. When possible, pull the school-aged child into the interview by asking age-appropriate questions.^{24,25} You should ask caregivers to confirm or elaborate as needed. A final tip for this age group and for school-aged children is to brush up on your “kid culture.” Correctly identifying a character on a piece of clothing or backpack can do wonders for your relationship with a child.

See Chapter 25, Children: Infancy through Adolescence, for further discussion of young and school-aged children, pp. 995–1039.



FIGURE 1-6. Establishing rapport with child and parent. (Used with permission from Shutterstock. By VGstockstudio.)

Adolescents. Adolescents generally want to be treated as adults and to be given respect and choices. Commonly, the most challenging part of this encounter for clinicians is balancing the needs of the family and the autonomy of the adolescent. It is important that you direct questions to and obtain responses from your adolescent patient while at the same time ensuring that family members and caregivers feel comfortable and that their concerns are heard. Sometimes it is helpful to delineate those expectations at the start of the encounter. Let the family know that they will have the opportunity to speak with you; however, you would like to hear from your adolescent patient first. Provide ample opportunity for the adolescent to share questions or concerns with you through the use of broad open-ended questions.^{26–28}

Additionally, a significant part of these clinical encounters is the increasing amount of time you will spend with your adolescent patient alone without any family members present. During this time, it is critical that you acknowledge the confidentiality and trust inherent to that space.

See Chapter 25, *Children: Infancy through Adolescence*, for further discussion of adolescents, pp. 1041–1060.

Older Adults. As a student, you are likely to be much younger than patients in this age group (Fig. 1-7). Be sure to elicit from older patients their preferred way of being addressed. As mentioned earlier, calling an older adult patient overly familiar names can be perceived as depersonalizing and demeaning.²¹ Take the time to adjust the environment of the office, hospital, or nursing home to put your older adult patient at ease. Recall the physiologic changes in aging. Provide a well-lit, moderately warm setting with minimal background noise, chairs with arms, and access to the examining table. Provide enough space in the examination room for the older adult to safely navigate especially if ambulating with an assistive device such as a cane or a walker. Allow time for open-ended questions and reminiscing; include family and caregivers when indicated, especially if the patient has cognitive impairment.

See Chapter 27, *Older Adult*, for further discussion of this topic, pp. 1124–1162.



FIGURE 1-7. Allow time for reminiscing in older adult patient encounters. (Used with permission from Shutterstock. By Rocketclips, Inc.)

Patients with Physical and Sensory Disabilities. Use “people-first” language especially when referring to patients with disabilities (e.g., person

who is blind, person who uses a wheelchair, person with hearing loss) unless the patient asks to be referred to in another manner. Always presume that patients with physical and/or sensory disabilities are competent to handle their own medical care. It is important to avoid making assumptions about what assistance the patient needs. Ask how you can help and respect their answers. You should always speak directly with the patient with and not to an aide companion. If a patient came into the room alone, do not ask whether they are accompanied. [Box 1-4](#) provides guidelines on establishing rapport with patients with disabilities.

See [Chapter 2, Interviewing, Communication, and Interpersonal Skills](#) for additional discussion and examples of people-first language, pp. 50–51.

Box 1-4. Establishing Rapport with Patients with Physical and Sensory Disabilities

- Based on 2010 global population estimates more than a billion people (15% of the world's population) are estimated to live with some form of disability.²⁹
- In the United States, it is estimated that the overall rate of people with disabilities in 2016 was 12.8% of the population.³⁰

Patients Who Are Blind or Have Low Vision

- Always verbally identify yourself when you approach and introduce other people in the room.
- Do not leave without letting the patient know.
- Ask before you help. Always ask how the patient would like to be assisted.
- Be prepared to provide written materials in an auditory, tactile, or electronic format of the patient's preference (audio file, Braille, large print).
- Explain what is about to happen before beginning the encounter and ask if the patient has any questions.
- Tell the patient where personal effects (clothes and other belongings) are in the room and do not move them without telling the patient.
- Staff should be welcoming and describe the physical environment (doors, steps, ramps, bathroom location, etc.).
- Never distract or touch a service animal without asking the owner.

Patients Who Are Hard of Hearing

- Ask how best to communicate.
- Be prepared to give written materials as long as they are not the primary form of communication.
- Inform patients that sign language interpreting and real-time captioning services are available.

- If requested, promptly provide sign language interpreting or real-time captioning service for effective communication.
- Do not talk at a distance from the patient or from another room.
- Look directly at the patient when speaking so your mouth is visible.
- Speak normally and clearly. Do not shout, exaggerate mouth movements, or speak rapidly.
- Minimize background noise and glare.

Patients Who Are Deaf

- Ask how best to communicate.
- Inform patients that sign language interpreting and real-time captioning services are available.
- If requested, promptly provide sign language interpreting or real-time captioning service for effective communication.
- Family members should not be used to interpret.
- Address the patient, not the interpreter.
- Be prepared to give written materials as long as they are not the primary form of communication.

Patients Who Use Wheelchairs

- Make sure there is a path of access to the room.
- Respect personal space, including wheelchair and assistive devices.
- Do not propel the wheelchair unless asked to do so.
- Provide accessible equipment as needed.
- Provide assistance as needed, such as by clearing obstacles from the path of travel or helping patients transfer to equipment if accessible equipment is unavailable.
- Do not separate patients from their wheelchairs.

Source: Reprinted with permission from Access to Medical Care: Adults with Physical Disabilities. Berkeley: World Institute on Disability; 2016. Available at: <https://worldinstituteondisabilityblog.files.wordpress.com/2016/01/access-to-medical-care-curriculum-pdf-format.pdf>. Accessed April 30, 2019.



FIGURE 1-8. Create a welcoming environment for LGBTQ patients. (Used with permission from istockphoto. By yacobchuk.)

Box 1-5. Lesbian, Gay, Bisexual, and Transgender Health

Several recent surveys provide some of the first national data sets on the lesbian, gay, bisexual, and transgender (LGBT) population.

- For the first time, in 2013, the National Health Interview Survey included a measure of sexual orientation: in a sample of more than 34,000 adults, 1.6% identified as gay or lesbian, 0.7% identified as bisexual, and 1.1% responded either other or did not know. Most gay and lesbian respondents were between the ages of 18 and 64 years, with a higher percentage of bisexual respondents between 18 and 44 years.³⁵
- In 2012, the Gallup Daily Tracking Survey initiated the largest single study of the distribution of the LGBT population in the United States.^{36,37} The Survey added an LGBT identity question that generated 120,000 responses: 3.4% answered “yes” when asked if they identify as LGBT. Of those identifying as LGBT, 53% were women and 6.4% were ages 18 to 29 years. Nearly 13% were in a domestic partnership or living with a partner. Non-whites were more likely to identify as LGBT: African American 4.6%; Asians 4.3%; Hispanics 4.9%; and non-Hispanic white 3.2%.
- The 2013 American Community Survey of the U.S. Census Bureau reported more than 726,000 households with same-sex couples; 34% had same-sex spouses.³⁸ In its 2011 report on LGBT health disparities, the Institute of Medicine called for better measures of health care disparities among the diverse LGBT subpopulations to elucidate their differing health behaviors and health care needs.³⁹
- LGBT patients have higher rates of depression, suicide, anxiety, drug use, sexual victimization, and risk of infection with HIV and STIs.^{40,41}
- One-third (33%) of transgender people who saw a health care provider in the past year reported having at least one negative experience related to being transgender, such as “being refused treatment, verbally harassed, or physically or sexually assaulted, or having to teach the provider about transgender people in order to get appropriate care, with higher rates for people of color and people with disabilities.”⁴²
- The Institute of Medicine has stated that barriers to accessing quality health care for LGBT adults are “a lack of providers who are knowledgeable about LGBT health needs as well as a fear of discrimination in health care settings.”³⁹

Lesbian, Gay, Bisexual, and Transgender Adults. During clinical encounters, LGBT and sexual minority patients often experience significant anxiety related to fears of being accepted; they may be uncomfortable disclosing their sexual behaviors and may still be fluctuating in their sexual identity (Fig. 1-8). When they experience bias or discrimination, they are unlikely to reveal their sexual identity or health concerns.^{31–33} Furthermore, reports indicate that clinicians are often unprepared to respond to questions about fertility and transgender issues like hormonal therapy and gender-affirming procedures. Expand your knowledge and clinical skills about gay, lesbian, and transgender health as you talk with your patients and pursue the many resources available (Box 1-5).³⁴

Stage 2: Gathering Information

This stage has two functions: *gathering and providing information*.¹⁴ Clinicians gather information from their patients about symptoms, experience and expectations for establishing a diagnosis and treatment plan. Patients, on the other hand, need information that clarifies their health problems, reduces possible uncertainties, and supports their coping efforts. This stage is also the basis for shared decision making later in the clinical encounter.

Initiate Information Gathering.

Once you have established rapport, you are ready to pursue the patient's reason for seeking care, traditionally called the *chief complaint* or *chief concern*. In the ambulatory setting, where there are often three or four reasons for the visit, the phrase *presenting problem(s)* may be preferable. One benefit to this phrase is that it does not characterize the patient as a complainer. This may also be the time to keep track of your patient's responses to your questions. As a novice, you may need to write down much of what you learn during the interview (Fig. 1-9). Experienced clinicians usually recall much of the interview without any notes, but few remember all the details of a comprehensive history (Box 1-6).

See Chapter 3, Health History for the biomedical perspective of gathering information regarding the chief complaint, pp. 84–85.



FIGURE 1-9. Maintain good eye contact. (Used with permission from Shutterstock. By eggeegg.)

Box 1-6. A Note about Taking Notes

- Jot down or type short phrases, specific dates, or words; but do not let note-taking or the keyboard and computer screen distract you from the patient.
- Maintain good eye contact. If the patient is talking about sensitive or disturbing material, put down your pen or move away from the keyboard.
- For patients who find note taking uncomfortable, explore their concerns and explain your need to make an accurate record.
- When using an electronic health record, face the patient directly as you elicit the patient's story, maintaining good eye contact and observing nonverbal behaviors; turn to the screen only after engaging the patient in the goals for the visit.
- Look up at the patient as often as possible, readjusting your screen and position if needed.⁴³

Establish the Agenda for the Patient Encounter.

Begin with open-ended questions that allow full freedom of response: “What are your special concerns today?”, “How can I help you?”, or “Are there specific concerns that prompted your appointment today?” These questions encourage the patient to talk about *any* kinds of concerns, not just clinical ones. Note that the first problem the patient mentions may not be the one that is most important.⁴⁴ Often, patients give one reason for the visit to a member of the clinical care team, and another to you. For some visits, patients do not have a specific concern and only want a “check-up.”

Identifying all the concerns at the outset allows you and the patient to decide which ones are most pressing and which ones can be postponed to a later visit. Questions such as “Is there anything else?”, “Have we discussed everything?”, or “Is there anything we missed?” help you uncover the patient's full agenda and “the true reason” for the visit. You may want to address different goals, like discussing an elevated blood pressure or an abnormal test result. Identifying the full agenda protects time for the most important issues. However, even negotiating the agenda at the outset does not avert “oh by the way” concerns that suddenly emerge at the end of the visit.

Invite the Patient's Story.

Once you have prioritized the agenda, invite the patient's story by asking about the foremost concern, “*Tell me more about...*” **Encourage patients to tell their stories in their own words, using an open-ended approach.** Avoid biasing the patient's story—do not inject new information or interrupt. Instead, use active listening skills: lean forward as you listen; add continuers such as nodding your head and phrases like “uh huh,” “go on,” or “I see.”

Train yourself to follow the patient's leads. If you ask specific questions prematurely, you risk suppressing details in the patient's own words. Studies show that clinicians wait only 18 seconds before they interrupt.⁴⁴ Once interrupted, patients usually do not resume their stories. After the patient's initial description, explore the patient's story in more depth. Ask, "How would you describe the pain?", "What happened next?", or "What else did you notice?" so that the patient enriches important details.

See Chapter 2, Interviewing, Communication, and Interpersonal Skills, for a discussion of continuers, pp. 45–47.

Gather Information about the Patient's Perspective of Illness.

Patients do not seek a clinician with just a symptom. Rather, your patients come with ideas about their symptoms shaped by their own concepts of health and frames of reference. You, as their clinician, also have your own frame of reference. Like that of your patients, it is shaped by your family values, cultural background, and personal experiences. Because our frames of reference differ from our patients', exploring their perspectives of their illness prevents misinterpretation or miscommunication. Clues during the clinical encounter can illuminate their perspectives (Box 1-7).

Box 1-7. Clues to the Patient's Perspective on Illness

- Direct statement(s) by the patient of explanations, emotions, expectations, and effects of the illness
- Expression of feelings about the illness without naming the illness
- Attempts to explain or understand symptoms
- Speech clues (e.g., repetition, prolonged reflective pauses)
- Sharing a personal story
- Behavioral clues indicative of unidentified concerns, dissatisfaction, or unmet needs such as reluctance to accept recommendations, seeking a second opinion, or early return appointment

Source: Lang F et al. *Arch Fam Med*. 2000;9:222.

To explore the patient's perspective, use different types of questions. A mnemonic for the patient's perspective on the illness is *FIFE—Feelings, Ideas, effect on Function, and Expectations* (Box 1-8). The combination of concerns and expectations has been shown to have a major influence on the patient's decision to seek help from a clinician.

Box 1-8. Exploring the Patient's Perspective (F-I-F-E)^{3,6}

- The patient's **F**eelings, including fears or concerns, about the problem
- The patient's **I**deas about the nature and the cause of the problem
- The effect of the problem on the patient's life and **F**unction
- The patient's **E**xpectations of the disease, of the clinician, or of health care, often based on prior personal or family experiences

To uncover the patient's feelings, ask, "What concerns you most about the pain?" or "How has this been for you?"

For views about the cause of the problem, ask, "Why do you think you have this [stomachache]?" You might ask, "What have you tried to help?" since these choices suggest how the patient perceives the cause. Some patients worry that their pain is a symptom of serious disease. Others just want relief.

To determine how the illness affects the patient's lifestyle, particularly if the illness is chronic, ask, "What did you do before that you can't do now? How has your [backache, shortness of breath, etc.] affected you? Your life at home? Your social activities? Your role as a parent? Your function in intimate relationships? The way you feel about yourself as a person?"

To find out what the patient expects from you or from the encounter in general, consider asking, "I am glad the pain is almost gone, how specifically can I help you now?" Even if the pain is gone, the patient may still need a work excuse to take to an employer.

Identify and Respond to the Patient's Emotional Cues.

Illness is often accompanied by emotional distress; 30% to 40% of patients have anxiety and depression in primary care practices.⁴⁵ Visits tend to be longer when clinicians miss emotional clues. Patients may withhold their true concerns in up to 75% of acute care visits even though they give clues to these concerns that are direct, indirect, verbal, nonverbal, or disguised as related ideas or emotions.⁴⁶ Check on these clues and feelings by asking, "How did you feel about that?" or "Many people would be frustrated by something like this." See [Box 1-9](#) for suggested techniques.

See Chapter 2, Interviewing, Communication, and Interpersonal Skills for specific strategies to respond to emotional cues, pp. 47–48.

Box 1-9. Responding to Emotional Cues Using NURSE Statements^{47,48}

Learn to respond attentively to emotional cues using techniques like reflection, feedback, and “continuers” that convey support. A mnemonic for responding to emotional cues is NURSE:

Name: *“That sounds like a scary experience”*

Understand or legitimize: *“It’s understandable that you feel that way”*

Respect: *“You’ve done better than most people would with this”*

Support: *“I will continue to work with you on this”*

Explore: *“How else were you feeling about it?”*

Gather Information by Exploring the Biomedical Perspective.

The *health history format* is a structured framework for organizing patient information in written or verbal form. This format focuses your attention on the specific kinds of information you need to obtain, facilitates clinical reasoning, and standardizes communication to other health care providers involved in the patient’s care.

See health history format in Chapter 3, Health History, pp. 77–78.

Gather Important Background Information and Context.

The past medical history, family history, personal and social history, and review of systems give shape and depth to the patient’s story. The personal and social history is an opportunity for the clinician to see the patient as a person and gain deeper understanding of the patient’s outlook and background. Learning about the patient’s life circumstances, emotional health, perception of health care, health behaviors, and access to and utilization of health care strengthens your therapeutic alliance and improves health outcomes.⁴⁹

See discussion of patient’s relevant background information and context in Chapter 3, Health History, pp. 80–102.

Stage 3: Performing the Physical Examination

The physical examination also enhances your relationship with the patient (Fig. 1-10). Physical findings denote the presence or absence of disease and an opportunity for you to learn more about your patient's outlook and condition. Since the physical examination almost always follows the history, it provides an avenue for the patient to talk about deeper fears or more serious issues. Maintain your patient's comfort throughout, avoid embarrassment, and demonstrate facility with the skills of physical examination to enhance the patient's satisfaction with the clinical encounter.⁵⁰



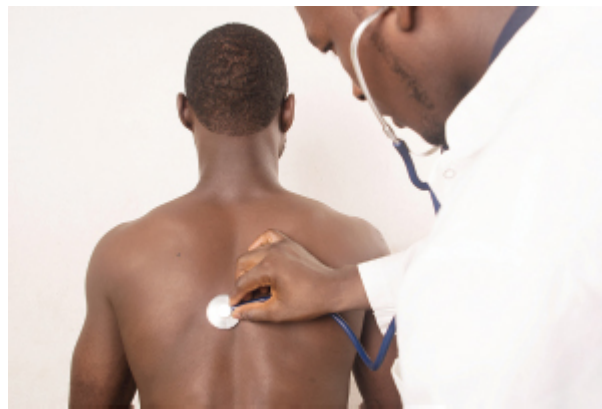

FIGURE 1-10. Performing the physical examination. (Used with permission from Shutterstock. By jeannelight01.)

See [Chapter 4, Physical Examination](#), pp. 113–125, and individual regional examination chapters.

Stage 4: Explaining and Planning

This stage includes the elaboration of the patient's chief concerns from the disease and illness perspectives. Your goal is to assess and respond to the patient's needs for information. To achieve a shared understanding, it is important to make it easy for the patient to understand and remember your explanations and to encourage mutual discussion rather than one-way communication. This will allow your patients to understand shared clinical decision making, determine how much they want to be involved, and hopefully increase their commitment to the plans made.

See Chapter 5, Clinical Reasoning, Assessment, and Plan, for discussion of the steps in clinical reasoning and pp. 136–144 and 148–152 for discussion of assessment and plan.

Provide Useful Information and Verify Patient Understanding.

Studies have shown that 40% to 80% of the clinical information patients receive during office visits is forgotten immediately, and nearly half of the information retained is incorrect.⁵¹ A useful technique to assess the patient's understanding is to “*teach back*,” whereby you invite the patient to tell you, in his or her own words, the plan of care (Box 1-10).^{52,53} Keep in mind “teach back” is not a test of the patient's knowledge. It is a test of how well you explained things in a manner your patient understands. The related “*show-me*” method allows staff to confirm that patients are able to follow specific instructions (e.g., how to use an inhaler).

See discussion of Patient with Low Health Literacy in Chapter 2, Interviewing, Communication, and Interpersonal Skills, p. 67.

Box 1-10. Teach-Back Method

- **Plan your approach.** Think about how you will ask your patient to teach back the information. An example would be: “We covered a lot today and I want to make sure that I explained things clearly. So, let's review what we discussed. Can you please describe the 3 things you agreed to do to help you control your diabetes?”
- **“Chunk and Check.”** Don't wait until the end of the visit to initiate teach-back. Chunk out information into small segments and have your patient teach it back. Repeat several times during a visit.
- **Clarify and check again.** If teach-back uncovers a misunderstanding, explain things again using a different approach. Ask patients to teach-back again until they are able to correctly describe the information in their own words. If they parrot your words back to you, they may not have understood.
- **Start slowly and use consistently.** At first, you may want to try teach-back with the last patient of the day. Once you are comfortable with the technique, use teach-back with everyone, every time!
- **Practice.** It will take a little time, but once it is part of your routine, teach-back can be done without awkwardness and does not lengthen a visit.
- **Use the *show-me* method.** When prescribing new medicines or changing a dose, research shows that even when patients correctly say when and how much medicine they will take, many will make mistakes when asked to demonstrate the dose.
- **Use handouts along with teach-back.** Write down key information to help patients remember instructions at home. Point out important information by reviewing written materials to reinforce your patients' understanding. You can allow patients to refer to

handouts when using teach-back, but make sure they use their own words and are not reading the material back verbatim.

Source: Use the Teach-Back Method: Tool #5. Content last reviewed February 2015. Agency for Healthcare Research and Quality, Rockville, MD. Available at <http://www.ahrq.gov/professionals/quality-patient-safety/quality-resources/tools/literacy-toolkit/healthlittoolkit2-tool5.html>. Accessed March 30, 2019.

Negotiate the Plan of Action through Shared Decision Making.

Interactive history taking allows you and the patient to create a shared picture of the patient's problems. This multifaceted picture then forms the basis for planning further evaluation and negotiating a treatment plan.

Shared decision making has been called the pinnacle of patient-centered care.⁵⁴ Experts recommend a three-step process: introducing choices and describing options using patient decision support tools when available; exploring patient preferences; and moving to a decision, checking that the patient is ready to make a decision and offering more time, if needed.⁵⁵ Shared decision making promotes optimal therapy, adherence to treatment, and patient satisfaction, especially since there is often no single “right” plan, but a range of variations and options. You may need to explain your recommendations several times to make sure the patient agrees to and understands what lies ahead.

Stage 5: Closing the Encounter

You may find that ending the interview, and later concluding the encounter, are difficult. Patients often have many questions, and if you have done your job well, they feel engaged and affirmed as they talk with you. Let the patient know that the end of the interview or the visit is approaching to allow time for any final questions.

Although the patient should have a chance to ask any final questions, the last few minutes are not a good time to bring up new topics. If this happens and the concern is not life threatening, simply assure the patient of your interest and make plans to address the problem at a future time. “That knee pain sounds concerning. Why don’t you make an appointment for next week so we can discuss it?” Reaffirming your ongoing commitment to the patient’s health shows your involvement and esteem.

Make sure the patient is aware of the mutual plans you have developed. For example, before gathering your papers or standing to leave the room, you can say, “We need to stop now. Do you have any questions about what we’ve covered?” As you close, summarizing plans for future evaluation, treatments, and follow-up is helpful.

Taking Time for Self-Reflection.

The role of self-reflection, or mindfulness, in developing clinical empathy cannot be overemphasized. *Mindfulness* refers to the state of being “purposefully and nonjudgmentally attentive to [one’s] own experience, thoughts, and feelings.”⁵⁶ As you encounter people of diverse ages, gender identities, social class, race, and ethnicity, being consistently respectful and open to individual differences is an ongoing challenge of clinical care. Because we bring our own values, assumptions, and biases to every encounter, we must look inward to see how our own expectations and reactions affect what we hear and how we behave. Self-reflection is a continual part of professional development in clinical work. It brings a deepening personal awareness to our work with patients. This personal awareness is one of the most rewarding aspects of patient care.⁵⁷

DISPARITIES IN HEALTH CARE

Disparities in risks of disease, morbidity, and mortality are marked and broadly documented across different population groups, reflecting inequities in health care access, income level, type of insurance, educational level, language proficiency, and provider decision making.^{58,59} This section focuses on important factors that potentiate unequal treatment in the clinical encounter and approaches to help mitigate them.

Disparities in Health Care

- Social Determinants of Health
- Racism and Bias
- Cultural Humility

Social Determinants of Health

There is a growing understanding of the remarkable sensitivity of health to the social environment and to what have become known as the *social determinants of health (SDOH)*. The World Health Organization (WHO) defines social determinants of health ([Fig. 1-11](#)) as “the conditions in which people are born, grow, work, live, and age, and the wider set of forces and systems shaping the conditions of daily life. These forces and systems include economic policies and systems, development agendas, social norms, social policies and political systems.” Simply, these are the social, economic, and political conditions that influence the health of individuals and populations ([Box 1-11](#)).⁶⁰ You will quickly learn that, far more common than their individual genetic susceptibilities, your patient’s health is strongly influenced by social determinants of health such as stress, early life, social exclusion, working conditions, unemployment, social support, addiction, healthy food, and transport policy.

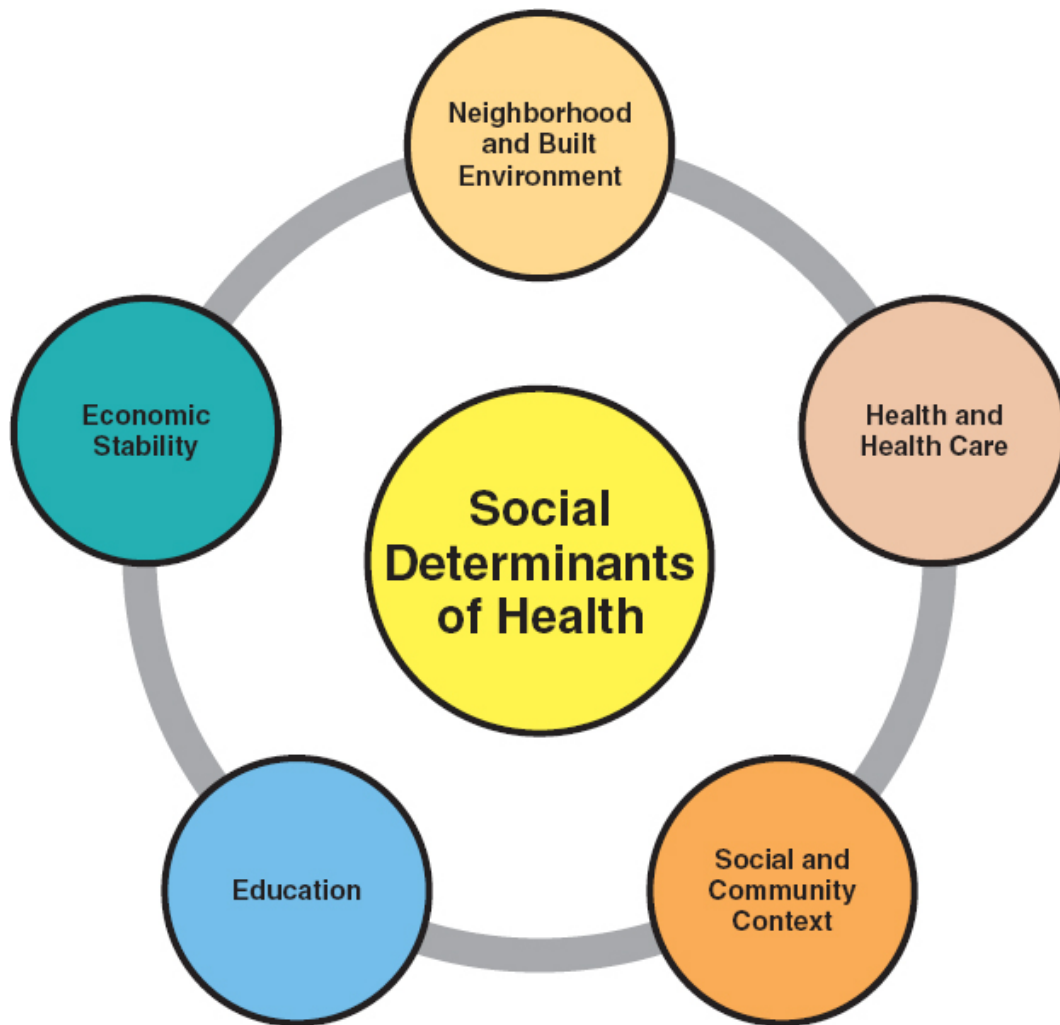

FIGURE 1-11. Social Determinants of Health. (Adapted from HealthyPeople2020 at <https://www.healthypeople.gov>.)

Box 1-11. Key Social Health Determinants

- Economic stability (employment, food insecurity, housing instability, poverty)
- Education (early childhood education and development, enrollment in higher education, high school graduation, language and literacy)
- Social and community context (civic participation, discrimination, incarceration, social cohesion)
- Health and health care (access to health care, access to primary care, health literacy)
- Neighborhood and built environment (access to foods that support healthy eating, patterns, crime and violence, environmental conditions, quality of housing)

Source: Secretary's Advisory Committee on Health Promotion and Disease Prevention Objectives for 2020. Healthy People 2020: An Opportunity to Address the Societal Determinants of Health in the United States. July 26, 2010. Available at

Although challenging for both decision makers and public health advocates, the “development of policies and action for health needs to address the social determinants of health, attacking the causes of ill health before they can lead to problems.”⁶¹ An increasing body of evidence guides clinicians and other health care professionals to improve patient health and reduce inequities at the patient, practice and community levels. At the *patient level*, clinicians can be alert to clinical flags, ask patients about social challenges in a sensitive and caring way, and help them access benefits and support services. At the *practice level*, clinicians can offer culturally safe services, use patient navigators, and ensure that care is accessible to those most in need. At the *community level*, partnering with local organizations and public health agencies, getting involved in health planning, and improving environments for health is possible.⁶²

Racism and Bias

Implicit bias is a set of unconscious beliefs or associations that lead to a negative evaluation of a person on the basis of their perceived group identity.⁶³ Research has shown that implicit clinician biases can have a negative effect on the patient encounter, and more broadly, contribute to health care disparities among various demographic groups.⁶⁴ A patient assuming a female doctor is a nurse upon meeting or a doctor audibly sighing in frustration about a patient’s substance use disorder are examples of implicit bias. These examples reveal unconscious stereotypes generated by the knowledge, beliefs, and expectations of that individual.⁶⁵ These unconscious biases can permeate the patient encounter through nonverbal behaviors such as poor eye contact, speech errors, and other subtle avoidance behaviors that convey distrust or dislike.⁶⁶ More importantly, while they may appear minimal in scale, the aggregation of these implicit biases, and others like it, can lead to a structural system of privilege (*institutional bias*) that leads to a misallocation of care, particularly for the most marginalized demographic groups.⁶⁷ Thus, in order to address these disparities, we must investigate the role implicit bias plays in our patient care.^{68,69}

One of the challenges to addressing implicit bias in health care is its relation to explicit bias. *Explicit bias* is the conscious or deliberate decisions or preferences founded on beliefs, stereotypes or associations on the basis of a perceived group identity. A patient who refuses to see a African American doctor because they “want a qualified doctor” or a clinician who believes that all gay males are at risk of HIV are examples of explicit bias. Although implicit bias lies within the subconscious of the subject, explicit bias can be acted on consciously.

A growing body of literature illustrates how patient characteristics (race, gender, sexual orientation, age, etc.) can influence various aspects of the patient encounter such as: questions within the clinical interview, diagnostic decision making, symptom management, treatment recommendations, referral to specialty care, and nonverbal behaviors (poor eye contact, speech errors, etc.).⁶⁶ In particular, this becomes problematic when physicians use different communication styles and provide different information reflecting their biases about different patient groups.

To address implicit bias in clinical encounters, we must first understand how this type of bias arises. As we process countless pieces of information, unconscious mental processes help sort and organize patterns to improve cognitive efficiency. These unconscious processes help us predict and prepare for whatever encounters may arise from the information that is processed. Thus, implicit bias is one byproduct of such a cognitive system. As a society, we are constantly exposed to imagery, values, media, and emotions that depict wide-ranging stereotypes associated with different demographic groups. Particularly in an environment where this is commonplace, it is not difficult to see how these implicit biases are formed.

There are several skills that clinicians can use to mitigate the impact of bias in their clinical encounters ([Box 1-12](#)).

Box 1-12. Skills and Practices to Mitigate Bias in Your Clinical Encounters^{68–70}

Reflect on
patterns of

Pay attention to how you feel and how you behave around patients of different identities. The patterns you recognize may reflect biases that impact your interactions with patients as well as your clinical reasoning.

emotion and behavior.	Being aware of these biases is the first step in reducing their impact on patient care.
Pause before starting an encounter and prepare for potential triggers of bias	Once you are aware of your potential biases, pay attention to situations that may trigger them. Simply being aware of a bias can help minimize its effect. You may take deliberate actions to reduce the impact of your biases.
Generate alternative hypotheses for biases anchored in behavior	Many biases are anchored in clinician assumptions about observed patient behavior (nonadherence, substance use, etc.). Make it a habit to consider what structural forces (socioeconomic status, race/racism, homophobia, etc.) impact patient behaviors, and how they can challenge assumptions you make about patients.
Practice universal communication and interpersonal skills	Often, clinicians will not recognize when a bias is at play in a clinical encounter. The foundational communication and interpersonal skills described in this book (see Chapter 2 , Interviewing, Communication, and Interpersonal Skills, p. 43) can reduce the impact of such truly unconscious biases on the way you interact with patients.
Explore your patients' identities	Many biases are anchored in clinician assumptions about patient identities. By simply asking patients to clarify what their identities mean to them, clinicians can dismantle their assumptions and better understand their patients. Many approaches to exploring patient identities are presented in this book (see pp. 2–3).
Explore your patients' experiences of bias	Clinical encounters are influenced by patients' prior experiences of implicit and explicit bias in their health care. Exploring and understanding these experiences can help you be a better partner with your patients. "Unfortunately, many of my patients have had negative experiences with health care. What have been your experiences with health care?"

Cultural Humility

The practice of cultural humility helps mitigate implicit bias, promotes empathy, and aids clinicians in acknowledging and respecting patients' individuality.⁷¹ *Cultural humility* is defined as a "process that requires humility as individuals continually engage in self-reflection and self-critique as lifelong learners and reflective practitioners" in an effort to address power imbalances and to advocate for others.⁷¹ It is a process that includes "the difficult work of examining cultural beliefs and cultural systems of both patients and providers to locate the points of cultural dissonance or synergy that contribute to patients' health outcomes."⁷² [It has been proposed that to](#)

moderate disparities in health care, clinicians should engage in self-reflection, critical thinking, and cultural humility as they experience diversity in their clinical practices.^{73–75} This process calls for clinicians to “bring into check the power imbalances that exist in the dynamics of (clinician)–patient communication” and maintain mutually respectful and dynamic partnerships with patients and communities (Box 1-13).^{76–80}

Box 1-13. Three Dimensions of Cultural Humility

1. **Self-awareness.** Learn about your own biases; we all have them.
2. **Respectful communication.** Work to eliminate assumptions about what is “normal.” Learn directly from your patients; they are the experts on their culture and illness.
3. **Collaborative partnerships.** Build your patient relationships on respect and mutually acceptable plans.

Self-Awareness.

Cultural humility starts by exploring your own cultural identity. How do you describe yourself in terms of ethnicity, class, region or country of origin, religion, and political affiliation? Don’t forget the characteristics we often take for granted—gender identity, life roles, sexual orientation, physical ability, and racial identity—especially if we belong to majority groups. What aspects of your family of origin do you identify with, and how are you different from your family of origin? How do these identities influence your beliefs and behaviors?

A more challenging task is to bring our own values and biases to a conscious level. *Values* are the standards we use to measure our own and others’ beliefs and behaviors. *Biases* are the attitudes or feelings that we attach to perceived differences. Being attuned to difference is normal; in fact, in the distant past, reacting to differences may have ensured survival. Instinctively knowing members of one’s own group is a survival skill that we may have outgrown as a society, but that is still actively at work.

Respectful Communication.

Given the complexities of global society, no one can possibly know the health beliefs and practices of every culture and subculture. **Let your patients be the experts on their own unique cultural perspectives.** Even if patients have trouble describing their values or beliefs, they can often respond to

specific questions. Find out about the patient's cultural background. Maintain an open, respectful, and inquiring attitude. "What did you hope to get from this visit?" If you have established rapport and trust, patients will be willing to teach you. Be aware of questions that contain assumptions. And always be ready to acknowledge your areas of ignorance or bias.

Learning about the patient's specific culture broadens the areas you, as a clinician, need to explore. Do some reading about the life experiences of individuals in ethnic or racial groups who live in your area. There may be historic reasons for loss of trust in clinicians or health care.⁸⁰ Learn about the explicit health agendas of different consumer groups. Talk with different kinds of healers and learn about their practices. Most importantly, be open to learning from each patient. Do not assume that your impressions about a given cultural group apply to the individual before you.

Collaborative Partnerships.

Through continual work on self-awareness and seeing through the "lens" of others, the clinician lays the foundation for the collaborative relationship that best supports the patient's health. Communication based on trust, respect, and your own willingness to re-examine assumptions allows patients to be more open to expressing views that diverge from the dominant culture. They may have strong feelings such as anger or shame. You, the clinician, must be willing to listen to and validate these emotions, and not let your own feelings of discomfort or time pressure prevent you from exploring painful areas. Be willing to re-examine your beliefs about the "right approach" to clinical care in a given situation. Make every effort to be flexible as you develop shared plans that reflect patients' knowledge about their best interests that are congruent with both their beliefs and effective clinical care. Remember that if the patient stops listening, fails to follow your advice, or does not return, your care has not been successful.

The 5Rs of Cultural Humility (*reflection, respect, regard, relevance, and resiliency*) is a coaching tool (Box 1-14) that provides clinicians with a concise framework with specific aims and asks incorporate skills identified at reducing implicit biases in health care.⁸¹

Box 1-14. The 5Rs of Cultural Humility

	Aim	Ask
Reflection	Clinicians will approach every encounter with humility and understanding that there is always something to learn from everyone.	What did I learn from each person in that encounter?
Respect	Clinicians will treat every person with the utmost respect and strive to preserve dignity at all times.	Did I treat everyone involved in that encounter respectfully?
Regard	Clinicians will hold every person in their highest regard, be aware of, and not allow unconscious biases to interfere in any interactions.	Did unconscious biases drive this interaction?
Relevance	Clinicians will expect cultural humility to be relevant and apply this practice to every encounter.	How was cultural humility relevant in this encounter?
Resiliency	Clinicians will embody the practice of cultural humility to enhance personal resiliency and global compassion.	How was my personal resiliency affected by this interaction?

Source: The 5Rs of Cultural Humility. Reprinted with permission from Society of Hospital Medicine. Available at <https://www.hospitalmedicine.org/practice-management/the-5-rs-of-cultural-humility/>. Accessed May 10, 2019.

OTHER MAJOR CONSIDERATIONS

Other Major Considerations

- Spirituality
- Medical Ethics
 - Decisional Capacity
 - Approach to a Clinical Ethical Dilemma
- Clinical Documentation including the EHR

Spirituality

The terms spirituality and religion are sometimes used synonymously. It is helpful, however, to distinguish the two. *Spirituality* encompasses religion, but is broader, focusing on larger universal themes such as meaning and purpose, transcendence (both transpersonal and intrapersonal), and

connection with others. It is the aspect of humanity that refers to the way individuals seek and express meaning and purpose and the way they experience their connectedness to the moment, to self, to others, to nature, and to the significant and sacred.⁸² *Religion* includes specific beliefs, practices, texts, and rituals, common to a community and in relationship to something larger than themselves (God, the holy, the transcendent, a higher power, etc.).

Paying attention to your patients' religion and spirituality are aspects of cultural competence in health care (Box 1-15).⁸³ It is important not to make several assumptions about your patients.

- *Don't assume that patients are religious.* In the United States, those who identify as “spiritual, but not religious” is on the rise; 27% of U.S. adults identify as such, representing an 8% increase between 2012 and 2017.⁸⁴ Many patients may find meaning, purpose, and/or connection through nonreligious beliefs, practices, and communities. For example, a patient may find her life purpose in taking care of her grandchildren or through connection and commitment to a fitness organization such as CrossFit.⁸⁵
- *Don't assume that patients are not religious.* Nearly three-quarters of U.S. adults identify as religious, with the majority identifying as Christian.⁸⁶
- *Don't assume that if a patient does identify as religious or spiritual you know exactly what that means to that particular patient.* Despite how patients identify, individuals tend to customize their religious or spiritual practices and beliefs, which is one reason why it is important to take a spiritual history.
- *Don't assume that religion or spirituality has a neutral or no effect on health.* Religion and spirituality are considered *social determinants of health* which may contribute to negative or positive health outcomes.⁸⁷ For example, Seventh-Day Adventists, who typically embrace a vegetarian diet for religious reasons, may live an average of 10 years longer than most Americans.⁸⁸ Conversely, medically ill older adult patients who believe God has abandoned them have an increased risk of death.⁸⁹

Box 1-15. Guiding Questions in Assessing the Role of Spirituality in Your Patient

- What values guide your patient's health care decisions?
 - Does your patient consult a religious/spiritual leader before making important health care decisions?
 - Does your patient have particular religious/spiritual concerns about blood products or porcine implants?
- How do patient spiritual beliefs and practices influence how they cope with their illness and care for themselves?⁹⁰
 - Is there a significant community involved who may aid them while they are sick?
 - Is there a spiritual practice such as yoga or meditation that may aid them in their healing?
- Does your patient have spiritual struggle or distress and need a referral to a chaplain?
 - *Spiritual struggle* is defined as "... tensions, conflicts, and questions over sacred matters within oneself, with others, and with God."⁹¹ Examples include feeling abandoned by God or one's religious community, a belief that the universe is out to get you, or doubts about one's fundamental beliefs and values.
 - Spiritual struggle has been shown to increase depressive symptoms, emotional distress, and risk of mortality while decreasing physical health, quality of life, and recovery of independence in daily activities.⁹²

Medical Ethics

Although clinicians often know how to act ethically, the complexity and uncertainty of many clinical situations mean that they cannot rely on common sense morality to direct them. Although often your sense of right and wrong may be all that you need, even as students, you will face decisions that call for the application of ethical principles (Box 1-16).

Box 1-16. Core Values of Medical Ethics

- **Nonmaleficence** ("first, do no harm") directive that health care professionals should avoid causing harm to patients and minimize the negative effects of treatments.
- **Beneficence** dictum that clinicians are to act for the patients' good by preventing or treating disease.
- **Respect for autonomy** commitment to accept the choices patients with decisional capacity make about which treatments to undergo, including to reject treatment. The addition of this value to medical ethics changed the clinician–patient relationship from a paternalistic one to a more collaborative one.
- **Decisional capacity** ability to make an autonomous choice that clinicians should respect.⁹³

- **Confidentiality** duty to prevent the disclosure of patients' personal information to parties who are not authorized to learn that information.
- **Informed consent** principle that clinicians must elicit patients' voluntary and informed authorization to test or treat them for illness or injury. Because patients cannot consent to treatment without knowing what they are being treated for, this principle also encompasses the responsibility to inform patients of diagnoses, prognoses, and treatment alternatives.
- **Truth telling** value that clinicians should disclose information beyond that required by informed consent that may be relevant to patients (e.g., the number of similar procedures a physician has performed).
- **Justice** value that all patients with similar medical needs should receive similar medical treatment and should be treated fairly by clinicians.

Medical ethics, a subdiscipline of applied ethics, which is itself a subdiscipline of philosophy, is the system of norms that guide the practice and support clinician decision making. It has an ancient heritage typically dated to Hippocrates, namely, beneficence, confidentiality, and nonmaleficence that can be found in the Hippocratic Oath.⁹⁴ Hippocratic medicine was paternalistic, and this ethical orientation remained dominant with the professionalization of medicine in the 18th century, when University of Edinburgh-trained physicians, John Gregory and Thomas Percival, contributed to the development of a professional ethic dedicated to prioritizing patients' welfare, and the public good.⁹⁵

In the 20th century, medicine's dominant ethic of paternalism was challenged. Court decisions like *Schloendorff vs. Society of New York Hospital* established that clinicians must elicit *informed consent* for treatment from patients.⁹⁶ In the mid-20th century, revelations of physician misconduct, like that of the Nazi doctors and the U.S. Tuskegee Syphilis study, and the development of technology like mechanical ventilation, which could support people with irreversible comas indefinitely, generated the need to further reassess medical ethics.^{97,98} The American Medical Association's limited response and the absence of ethics from school curricula led to a "bioethics revolution" by philosophers and theologians that retained Hippocratic and professional values, while establishing *respect for autonomy* among the core values of medicine.^{99,100} The effect was to empower patients to make health choices that do reflect their own view of what is good for them. Respect for autonomy, in addition to the older principles of beneficence, nonmaleficence, and justice were established as the common core of health care ethics and became incorporated into most professional codes for health care providers.

Decisional Capacity.

Capacity is a clinical designation and can be assessed by clinicians, whereas *competence* is a judicial determination and can only be decided by a court. Some patients can provide a history but lack the ability to make informed health care decisions. You then need to determine whether a patient has *decisional capacity*. The elements that constitute decisional capacity are the capability to communicate a choice; understand the relevant information; appreciate the situation and its consequences; and reason about treatment options (Box 1-17).⁹³

Box 1-17. Elements of Decisional Capacity

Patients must have the ability to:

- Understand the relevant information about proposed diagnostic tests or treatment
- Appreciate their situation (including their underlying values and current clinical situation)
- Use reason to make a decision
- Communicate their choice

Source: Sessums LL et al. *JAMA*. 2011;306:420.

If a patient lacks capacity to make a health care decision, then identify the health care proxy or the agent with power of attorney for health care. If the patient has not identified a surrogate decision maker, then that role may shift to a spouse or family member. It is critical to remember that decisional capacity is both “temporal and situational.”¹⁰¹ It can fluctuate depending on the condition of the patient and the complexity of the decision involved. A patient who is quite ill may be unable to make decisions about care but can regain capacity with clinical improvement. A patient may be unable to make a complex decision, but still able to make simple decisions.

The Aid to Capacity Evaluation (ACE)¹⁰² is an instrument that has been validated against a gold standard, is free and available online, can be performed in less than 30 minutes, and uses the patient’s actual clinical scenario in the evaluation.

Approach to a Clinical Ethical Dilemma.

Medical ethics plays a role in all clinical encounters with patients, even though you may not have to explicitly consider the ethics of each clinical situation. As students, you are exposed to ethical challenges that you will

encounter later as practicing clinicians. Through training, acting according to these values becomes a natural part of being a clinician, but some patients' care is so complex that determining the ethical thing to do requires explicit, critical reflection. In situations where you need to explicitly consider the ethical aspects of the clinical situation, there are heuristics that provide guidance for how to reason through an ethical dilemma (Box 1-18).^{103,104} This practical method is not guaranteed to be optimal or perfect but instead sufficient for reaching an immediate goal. Where finding an optimal solution is impossible or impractical, heuristic methods can be used to speed up the process of finding a satisfactory solution.¹⁰⁵

Box 1-18. How to Resolve a Clinical Ethical Dilemma

1. Clearly state the ethical question
2. Collect relevant information
 - Medical facts
 - Patient preferences and interests (e.g., culture, religion, social support, financial concerns, quality of life)
 - Does the patient have capacity?
 - Does the patient have advance directives or a surrogate?
 - Other parties' preferences
3. Identify ethical principles and guidelines
 - Are there legal guidelines that apply to the case?
 - Are there institutional guidelines that apply to the case?
 - What ethical values are relevant to the case?
4. Delineate and relate options to values and principles
 - Identify course of action by prioritizing each of the ethical values.
 - If principle X is primary, then course of action Y is justified, etc.
5. Evaluate the different options
 - Formulate justification for best course of action by identifying the dominant principle based on legal, institutional, and ethical guidelines.
6. Make an action plan

Step 1: Clearly State the Ethical Question. This step asks clinicians to formulate an ethics question that summarizes the challenge they face in an ethically complex clinical situation. Because ethics is principally concerned about what constitutes right and wrong conduct, the question ought to be formulated as a question about what a person should do in the situation. For example: Should a nurse accept a patient's request to postpone a dressing change to a time that is less convenient for the nurse?

Step 2: Collect Relevant Information. It is not possible for clinicians to determine how to resolve a complex situation with insufficient information. This step asks clinicians to collect all of the information that they believe is relevant to the case. This includes clinical information relevant to the patient—diagnosis, prognosis, benefits and risks of treatment alternatives, including not treating. Facts about the patient and the patient's preferences and interests are also pertinent. You would want to know what the patient's goals are for care; for example, a patient with a terminal illness may prefer a treatment that will preserve an active lifestyle over a treatment that extends life with side effects. Moreover, patients may have cultural or religious commitments that influence their choices. Jehovah Witnesses are well known to refuse even lifesaving blood transfusions because of religious convictions. Patients also may or may not have the financial resources to support a treatment option they prefer. The interests and concerns of other stakeholders such as family members and caregivers can also be important. For example, a patient who needs rehabilitative care may wish to be discharged home with outpatient rehabilitation, but this treatment plan is not feasible if the spouse or child is unwilling or unable to assist the patient at home. It can require creative thinking to identify all of the relevant information.

Step 3: Identify Ethical Principles and Guidelines. Society grants professions broad discretion to regulate their practice and their members, but they are still subject to the law which usually sets a floor for acceptable conduct. Institutions also have policies and guidelines which set expectations for their members that prescribe or proscribe conduct. Health care professionals should obey the law and the policies of their institutions, so they must take these into account when reflecting on an ethically complex situation. While the law and institutional policies typically establish what health care professionals *cannot* choose to do, ethics aims to help guide them to make the best choice from their options. To determine this, one should brainstorm what the relevant ethics concepts might be.

Step 4: Delineate and Relate Options to Values and Principles. In this step, the clinicians should reflect on how the relevant principles identified in the prior step would guide their conduct in the case. This step helps to clarify just why the situation is ethically complex. Often, the source

of this complexity is that the relevant ethical concepts provide the clinician with conflicting guidance. Confidentiality might guide a clinician not to disclose a minor patient's sexual activity to the parents but minimizing harm might be interpreted to support the disclosure if the physician suspects the patient is acting out sexually because of personal difficulties. Sometimes this step can reveal that there is no ethical dilemma because once the guidance of the ethical concepts is established, it becomes clear that there is only one potential course of action.

Step 5: Evaluate the Different Options. Clinicians must ultimately act, and resolving a clinical situation that poses an ethical dilemma means that they must decide which ethical concept is the most important in the case and follow its guidance. Clinicians must attend to facts about the case and reflect on the relative significance of the ethical concepts in conflict and explain how they support the prioritization of one ethical value over another.

Step 6: Make an Action Plan. Once clinicians have decided what the ethical course of action is, they must decide how to go about acting—they must do the right thing in the right way. This will involve planning how to communicate a decision about what to do that may not be welcomed by patients, families, or colleagues. If it is anticipated that the decision may not be accepted positively, it is advisable that the clinician enlist institutional support from an ethics consultant or committee. If the patient will need extensive support services, social work services may be needed.

Review an example of an ethical dilemma you may encounter in your clinical training ([Box 1-19](#)). Reflect on how you would approach this dilemma. An approach to resolving this issue using the previously described heuristics is also provided.

Box 1-19. Ethics Case Analysis

Clinical Case Description

You are in your clinical rotation and your supervising clinician requested that you see RG. He is a 30-year-old man who came to the clinic for follow-up after being discharged from the hospital 2 months ago for a surgical repair of his torn rotator cuff. RG reports that he feels well, has stopped taking any pain medications, and is doing well in physical therapy. While at home, RG complains of occasional visual symptoms that remind him of

hallucinations he had when experimenting with hallucinogenic drugs in high school. During the health history interview, RG enthusiastically describes his symptoms and unabashedly recounts his history of drug use, which included multiple experiences with LSD, psilocybin, ayahuasca, ketamine, and phencyclidine. Your examination does not reveal any neurologic abnormality, and you doubt that RG's prior drug use is a cause of the visual symptoms, but you cannot rule it out either. At the end of your examination, RG tells you that he does not want any of his history of drug use documented in his electronic health record. He says that he has not experimented with drugs since high school over a decade ago, and he is planning to apply for a position in the local police department. RG is afraid past his drug use will disqualify him, and he is paranoid that the local police department will access his electronic health record by hacking into it, which would be illegal.

What is your course of action?

Ethical Analysis of Clinical Case

Step 1: Clearly state the ethical question: Should you record RG's report of drug experimentation in your note in his health record despite his request that you not do so?

Step 2: Collect relevant information: The case description summarizes the relevant medical facts. The patient's preference is to exclude his history of drug experimentation from his health record, and his reason for this appears to be a fear of financial loss from not gaining his preferred form of employment. The patient may overestimate the risk that his health record will be compromised, but this should not undermine the presumption that he has decisional capacity. Clinicians who will treat RG in the future have an interest in a complete, accurate health history for developing differential diagnoses for RG, especially if RG is not able to describe his past medical history.

Step 3: Identify ethical principles and guidelines: In the United States, the Health Insurance Portability and Accountability Act (HIPAA) established that patients have the right to a copy of their health records and to request corrections to inaccurate information. However, it does not establish that patients have a right to control the content of their health records. Health records can be subpoenaed under certain circumstances and can serve as legal documents in legal proceedings. *A general rule is that if something is not documented, then it did not happen.* In addition, insurance reviewers depend on the completeness and accuracy of a health record to determine if billed services are consistent with a patient's health insurance coverage. Some of the medical ethics principles that apply to this case include *beneficence*, *confidentiality* and *respect for autonomy*.

Step 4: Delineate and relate options to values and principles: Documenting RG's drug history in his health record is supported by the ethical concept of *beneficence*. Patients benefit when their health care professionals have a complete, accurate record of their health history to support clinical decision making. Patients may not always remember past details of their health history or know which details are relevant to their care. In addition, illness can compromise patients' ability to supply their health history, which their record can provide. *Confidentiality* may be construed to require you not to record RG's drug history to ensure that this information is only known to RG and to you. And, *respect for autonomy* may be interpreted to permit RG to make decisions about what information he wants included in his record. If confidentiality or respect for autonomy are determined to be the primary values in this case, then you should not document RG's drug history in his record, but if beneficence is paramount, then you should document it.

Step 5: Evaluate the different options: The resolution of this dilemma primarily depends on an accurate understanding of the scope of both confidentiality and respect for autonomy. The interpretation of how confidentiality in Step 4 would make confidentiality incompatible with the collaborative, team-based nature of contemporary clinical practice. Interdisciplinary

teams depend on the accuracy of their colleagues' entries into the health record when developing an appropriate treatment plan. All of the health care professionals caring for a patient operate within a circle of confidentiality that authorizes them to access this information. They and their institutions are responsible for ensuring that the health record is secure against unauthorized access; and, those clinicians not caring for the patient have a duty not to access the record. Respect for autonomy is not a concept that licenses patients to make clinical judgments about their care. Instead, it empowers an informed patient to decide which of a clinician's treatment recommendations best supports the patient's goals. Health care professionals are still obliged to consult evidence-based health care and standards of care when making recommendations for treatment to patients, so patients cannot request interventions that lie outside of those parameters.

These considerations indicate that confidentiality and respect for autonomy are not values that play an operative role in this case. The ethical value of beneficence is the pertinent one in this case, and the student should document RG's drug history in the record. Moreover, the potential for the health record to serve as a legal document and institutional policy are also compelling expectations for complying with thorough documentation.

Step 6: Make an action plan: You should then document RG's drug history in the health record, and you should also tell RG. You should acknowledge RG's concern about unauthorized access to his electronic health record, but also explain the security protocols the clinic has in place for preventing this from occurring. In addition, you should remind RG it would be illegal for a local police department to hack any electronic health record. Finally, you should enlist your supervising clinician in this conversation for support, since your supervising clinician has ultimate responsibility to ensure the accuracy of RG's health record.

Documenting the Clinical Encounter

A clear, well-organized health record is one of the most important adjuncts to patient care. Your goal is a clear, concise, but comprehensive report that documents key findings and communicates your assessment in a succinct format to clinicians, consultants, and other members of the health care team. It serves a dual purpose—it reflects your analysis of the patient's health status, tracking their progress and it documents the unique features of the patient's history, examination, laboratory and test results, assessment, and plan in a formal written format. The patient record facilitates clinical reasoning, promotes communication and coordination among the professionals who care for your patient, and documents the patient's problems and management for medicolegal purposes.

See [Table 1-1](#) for an example of a clinical documentation. The discussions of its components are in [Chapter 3, Health History](#); [Chapter 4, Physical Examination](#); and [Chapter 5, Clinical Reasoning, Assessment, and Plan](#). Other examples are in the

“Recording Your Clinical Findings” sections in all regional examination chapters.

Regardless of your experience, adopting certain principles will help you organize a good record. Think especially about the *order and clarity* of the record and the *amount of detail* needed. How much detail to include often varies at different points in training. As a student, you may wish (or be required) to be quite detailed. This builds your descriptive skills, vocabulary, and speed. Later, the pressures of workload and time management will lead to less but more focused detail. A good record always provides sufficient evidence from the history, physical examination, and laboratory findings to support all the problems or diagnoses identified.

Compose the clinical record as soon after seeing the patient as possible, before your findings fade from memory. At first you may take written notes but work toward recording each segment of the health history during the interview, leaving spaces for filling in details later. Jot down or type in the EHR the blood pressure, heart rate, and key abnormal findings to prompt your recall when you complete the record later.

See Chapter 5, Clinical Reasoning, Assessment, and Plan for common diagnostic errors in clinical care, p. 145.

Almost all clinical information is subject to error. Patients forget to mention symptoms, confuse the events of their illness, avoid recounting embarrassing facts, and may slant their stories to what they believe the clinician wants to hear. Clinicians misinterpret patient statements, overlook information, fail to ask “the one key question,” jump prematurely to conclusions and diagnoses, or forget an important part of the examination, such as the fundoscopic examination in a woman with headache, leading to diagnostic errors.^{106–114} You can avoid some of these errors by acquiring the habits summarized in Box 1-20.

Box 1-20. Checklist to Ensure a Quality Clinical Record

Is the Organization Clear?

Organization is imperative. Make sure that readers can easily find specific points of information. Keep the *subjective* items of the history, for example, in the history; do not let

them stray into the physical examination. Did you:

- Make the headings clear?
- Accent your organization with indentations and spacing?
- Arrange the *History Present Illness* in chronologic order, starting with the current episode, then filling in relevant background information?

Does the Included Information Contribute Directly to the Assessment?

Spell out the supporting evidence, both positive and negative, for each problem or diagnosis. Make sure there is sufficient detail to support your differential diagnosis and plan.

Are Pertinent Negatives Specifically Described?

Often, portions of the history or examination suggest that an abnormality might exist or develop in that area. For example, for the patient with notable bruises, record the “*pertinent negatives*,” such as the absence of injury or violence, familial bleeding disorders, or medications or nutritional deficits that might lead to bruising. For the patient who is depressed but not suicidal, recording both facts are important. In the patient with a transient mood swing, on the other hand, a comment on suicide is unnecessary.

Are There Overgeneralizations or Omissions of Important Data?

Remember that any information not recorded is information lost. No matter how vividly you can recall clinical details today, you will probably not remember them in a few months. The phrase “neurologic examination negative,” even in your own handwriting, may leave you wondering in a few months’ time, “*Did I really check the reflexes?*”

Is There Too Much Detail?

Is there excess information or redundancy? Is important information buried in a mass of detail, to be discovered by only the most persistent reader? Make your descriptions concise. “*Cervix pink and smooth*” indicates you saw no redness, ulcers, nodules, masses, cysts, or other suspicious lesions, but this description is shorter and more easily read. You can omit unimportant structures even though you examined them, such as normal eyebrows and eyelashes. *Concentrate on major negative findings* such as “no heart murmurs” rather than negative findings unrelated to the patient’s complaints or specific exclusions in your differential diagnosis.

Is the Written Style Succinct? Are Phrases, Short Words, and Abbreviations Used Appropriately? Is Data Unnecessarily Repeated?

Using words or brief phrases instead of whole sentences is common, but abbreviations and symbols should be used only if they are readily understood. Use shorter words when possible such as “*felt*” for “*palpated*” or “*heard*” for “*auscultated*.” Omit unnecessary words, such as those in parentheses in the examples below. This saves valuable time and space. For example, “*Cervix is pink* (in color).” “*Lungs are resonant* (to percussion).” “*Liver is tender* (to palpation).” “*Both* (right and left) *ears with cerumen*.” “*II/IV systolic ejection murmur* (audible).” “*Thorax symmetric* (bilaterally).” Describe what you observed, not what you did. “*Optic discs seen*” is less informative than “*disc margins sharp*.”

Are Clear Descriptions or Images Included Whenever Possible?

To ensure accurate evaluations and future comparisons, describe findings fully. Use measurements in centimeters, not in fruits, nuts, or vegetables.

- “*1 × 1 cm lymph node*” versus a “*pea-sized lymph node...*”
- Or “*2 × 2 cm mass on the left lobe of the prostate*” versus a “*walnut-sized prostate mass.*”

Images add greatly to the clarity of the record. If possible, take a picture or scan an image of the finding then upload to the patient’s electronic health record.

Is the Tone of the Write-Up Neutral and Professional?

It is important to be objective. Hostile or disapproving comments have no place in the patient’s record. Never use inflammatory or demeaning words or punctuation.

Comments such as “*Patient DRUNK and LATE TO CLINIC AGAIN!!*” are unprofessional and set a bad example for other clinicians reading the chart. They also might prove difficult to defend in a legal setting.

See Chapter 3, Health History, for History of Present Illness on pp. 82–87.

See discussion of pertinent negatives and positives in Chapter 5, Clinical Reasoning, Assessment, and Plan, pp. 86–87.

Documenting Clinical Information in the Electronic Health Record.

Clinicians today have come a long way from the days of documenting clinical encounters on paper. Gone are the days of clinicians frustratingly searching for paper charts and files, patient orders left in patient charts for an extended period of time waiting to be read and acted upon, illegible handwriting of health care team documentation and orders which have led to communication issues and increased medical errors, as well as work flow delays that has led to inefficient use of time and resources impacting patient care.^{115,116} The ubiquitous use of electronic health records (EHRs) in health institutions nowadays has certainly led to numerous opportunities to improve patient care and increase the accuracy of communication. Its use has facilitated the improvement of quality, safety, and efficiency of patient care.^{115,116} It has also improved the privacy of health information and allows greater patient access to their own health records (Fig. 1-12).



FIGURE 1-12. Maintaining patient-centeredness while using the EHR. (Used with permission from Shutterstock. By didesign021.)

The EHR has included numerous functions designed to assist clinicians achieve patient care efficiency (e.g., check boxes, automated history/physical examination functions, pre-worded phrases, templates, copying and pasting, and “note forwarding”). These functions also have the potential to be abused.¹¹⁷ As a novice student, you should be careful in utilizing these functions not only due to the potential liability risks but also because these functions may ultimately impact the care you and your team provide for your patient and can lead to harm. For example, using templates that automatically populate fields that you have not used during the encounter is misleading; copying and pasting information from a prior encounter may not accurately reflect the current status of the patient. Try to work on a set of identified EHR-related skills that could effectively enhance your use of the EHR for clinical care (Box 1-21).¹¹⁸

See Chapter 2, Interviewing, Communication, and Interpersonal Skills for maintaining patient-centeredness during the clinical encounter with the HER, pp. 68–69.

Box 1-21. Skills Required for Effective Use of the EHR

- Mastery of key elements of traditional patient encounter documentation, including familiarity with use of templates and checklists
- Comprehensive understanding of key/critical elements of order entry, including familiarity with use of order sets and pharmacy/prescription entries
- Familiarity with medication reconciliation and how/when it must be done
- Familiarity with how to access basic laboratory and radiologic data
- Familiarity with how to locate and interpret ancillary staff entries including vital signs, inputs/outputs, and nursing/allied health documentation
- Ability to locate and review historical data from prior hospitalizations or ambulatory visits including progress notes, admission note, consultation reports, procedure notes, and discharge summaries
- Familiarity with how to identify patient demographics including contact information

Source: From Hammoud MM et al. *Teach Learn Med.* 2012;24(3):257–266. Reprinted by permission of Taylor & Francis Ltd, <http://www.tandfonline.com>.

Table 1-1. Example of a Comprehensive Clinical Record: The Case of Patient MN

8/25/20 11:00 AM

MN, 54 years old, salesclerk

Source and Reliability.

Self-referred; reliable.

Chief Complaint

"My head has been aching for the past 3 months."

History of Present Illness

MN is a 54-year-old salesclerk with a remote history of intermittent headaches who states that her "head has been aching for the past 3 months." She was in good health until 3 months prior to consultation when she started experiencing episodes of headache. These episodes occur on both sides of the front of her head without any radiation. They are described as throbbing and mild to moderately severe in intensity (rated as 3 to 6 out of 10 in the 10-point pain scale). The headaches usually last 4–6 hours and started as one to two episodes a month but now average once a week. The episodes are usually related to stress. The headaches are relieved with sleep and placing a damp cool towel over her forehead. There is little relief from acetaminophen.

MN has missed work on several occasions because of associated nausea and occasional vomiting during the episodes. There are no associated visual changes, motor-sensory deficits, loss of consciousness or paresthesias. She had headaches with nausea and vomiting beginning at age 15 years. These recurred throughout her mid-20s, then decreased to one every 2 or 3 months, and almost disappeared. She thinks her headaches may be like those in the past but wants to be sure because her mother had a headache just before she died of a stroke. She is concerned because her headaches interfere with her work and make her irritable with her family. She reports increased pressure at work from a demanding supervisor as well as being worried about her daughter. She eats three meals a day and drinks three cups of coffee a day and tea at night. Due to the increasing frequency of the headaches, she decided to come to the clinic today.

Allergies: Ampicillin causes rash. No environmental or food allergies

Medications: Acetaminophen, 1 to 2 tablets every 4 to 6 hours as needed.

Past Medical History

Childhood Illnesses: Measles, chickenpox. No scarlet fever or rheumatic fever.

Adult Illnesses: *Medical:* Pyelonephritis, 2016, with fever and right flank pain; treated with ampicillin; developed generalized rash with itching several days later; no recurrence of infection. Last dental visit 2 years ago. *Surgical:* Tonsillectomy, age 6; appendectomy, age 13. Sutures for laceration, 2012, after stepping on piece of glass. *Ob/Gyn:* G3P3 (3–0–0–3), with normal vaginal deliveries. Three living children. Menarche age 12. Last menses 6 months ago. *Psychiatric:* None.

Health Maintenance: *Immunizations:* Age-appropriate immunizations up to date as per immunization registry. *Screening tests:* Last Pap smear, 2018, normal. Mammogram, 2019, normal.

Family History

Father died at age 43 years in a train accident. Mother died at age 67 years from stroke; had varicose veins, headaches.

One brother, age 61 years, with hypertension, otherwise well; one brother, age 58 years, well except for mild arthritis; one sister, died in infancy of unknown cause.

Husband died at age 54 of heart attack.

Daughter, age 33 years, with migraine headaches, otherwise well; son, age 31 years, with headaches; son, age 27 years, well.

No family history of diabetes, heart or kidney disease, cancer, epilepsy, or mental illness.

Personal and Social History

Born and raised in Las Cruces, was assigned female sex at birth, and currently identifies as female, finished high school, married at age 19 years. Worked as a salesclerk for 2 years, then moved with her husband to Española, had three children. Returned to work as a salesclerk 15 years ago to improve family finances. Children all married. Four years ago, her husband died suddenly of a heart attack, leaving little savings. MN has moved to a small apartment to be near daughter, Isabel. Isabel's husband, John, has an alcohol problem. MN's apartment is now a haven for Isabel and her two children, Kevin, age 6 years, and Lucia, age 3 years. MN feels responsible for helping them; she feels tense and nervous but denies feeling depressed. She has friends, but rarely discusses family problems: "I'd rather keep them to myself. I don't like gossip." During the FICA assessment she reports being raised as a Catholic, but that she stopped attending church after the death of her husband. Although she states her faith is still important to her now describes having no faith community or spiritual support system. She feels this has contributed to her sense of anxiety and agrees to meet with a chaplain. She is typically up at 7:00 AM, works 9:00 AM to 5:30 PM, and eats dinner alone.

Exercise and diet. Gets little exercise. Diet high in carbohydrates.

Safety measures. Uses seat belt regularly. Uses sunblock. Medications kept in an unlocked medicine cabinet. Cleaning solutions in unlocked cabinet below sink. Handgun stored in unlocked dresser in bedroom.

Tobacco. About 1 pack of cigarettes per day since age 18 (36 pack-years).

Alcohol/drugs. Wine on rare occasions. No illicit drugs.

Sexual history. Little interest in sex, and not sexually active. Her deceased husband was her only sexual partner. Never had STIs before. Could not recall if she has had testing done for STIs before. No concerns about HIV infection.

Review of Systems

General: Has gained 10 lb in the past 4 years.

Skin: No rashes or other changes.

Head, Eyes, Ears, Nose, Throat (HEENT): See **Present Illness**. **Head:** No history of head injury. **Eyes:** Reading glasses for 5 years, last checked 1 year ago. No symptoms.

Ears: Hearing good. No tinnitus, vertigo, infections. **Nose, sinuses:** No hay fever, sinus trouble. **Throat** (or mouth and pharynx): No tooth pain or gum bleeding.

Neck: No lumps, goiter, pain. No swollen glands.

Breasts: No lumps, pain, discharge.

Respiratory: No cough, wheezing, shortness of breath.

Cardiovascular: No dyspnea, orthopnea, chest pain, palpitations.

Gastrointestinal: Appetite good; no nausea, vomiting, indigestion. Bowel movement about once daily, though sometimes has hard stools for 2 to 3 days when especially tense; no diarrhea or bleeding. No pain, jaundice, gallbladder or liver problems.

Urinary: No frequency, dysuria, hematuria, or recent flank pain; occasionally loses urine when coughing.

Genital: No vaginal or pelvic infections. No dyspareunia.

Peripheral vascular: No history of phlebitis or leg pain.

Musculoskeletal: Mild low backaches, often at the end of the workday; no radiation into the legs; used to do back exercises, but not now. No other joint pain.

Psychiatric: No history of depression or treatment for psychiatric disorders.

Neurologic: No fainting, seizures, motor or sensory loss. No memory problems.

Hematologic: No easy bleeding or bruising.

Endocrine: No known heat or cold intolerance. No polyuria, polydipsia.

Physical Examination

General Survey: MN is a short, overweight, middle-aged woman, who is animated and responds quickly to questions. Her hair is well groomed. Her color is good, and she lies flat without discomfort.

Vital signs: Ht (without shoes) 157 cm (5'2"). Wt (dressed) 65 kg (143 lb). BMI 26. BP 164/98 right arm, supine; 160/96 left arm, supine; 152/88 right arm, supine with wide cuff. Heart rate (HR) 88 and regular. Respiratory rate (RR) 18. Temperature (oral) 98.6 °F.

Skin: Palms cold and moist, but color good. Scattered cherry angiomas over upper trunk. Nails without clubbing, cyanosis.

Head, Eyes, Ears, Nose, Throat (HEENT): **Head:** Hair of average texture. Scalp without lesions, normocephalic/atraumatic (NC/AT). **Eyes:** Vision 20/30 in each eye. Visual fields full by confrontation. Conjunctiva pink; sclera white. Pupils 4 mm constricting to 2 mm, round, regular, equally reactive to light. Extraocular movements intact. Disc margins sharp, without hemorrhages, exudates. No arteriolar narrowing or A-V nicking. **Ears:** Cerumen partially obscures right tympanic membrane (TM); left canal clear, TM with good cone of light. Acuity good to whispered voice. Weber midline. AC > BC. **Nose:** Mucosa pink, septum midline. No sinus tenderness. **Mouth:** Oral mucosa pink. Dentition good. Tongue midline. Tonsils absent. Pharynx without exudates.

Neck: Neck supple. Trachea midline. Thyroid isthmus barely palpable, lobes not felt.

Lymph nodes: No cervical, axillary or epitrochlear nodes.

Thorax and lungs: Thorax symmetric with good excursion. Lungs resonant on percussion. Breath sounds vesicular with no added sounds. Diaphragms descend 4 cm bilaterally.

Cardiovascular: Jugular venous pressure 1 cm above the sternal angle, with head of examining table raised to 30 degrees. Carotid upstrokes brisk, without bruits. Apical impulse discrete and tapping, barely palpable in the 5th left interspace, 8 cm lateral to the midsternal line. Good S₁, S₂; no S₃ or S₄. A II/VI medium-pitched midsystolic murmur at the 2nd right interspace; does not radiate to the neck. No diastolic murmurs.

Breasts: Pendulous, symmetric. No masses; nipples without discharge.

Abdomen: Protuberant. Well-healed scar, right lower quadrant. Bowel sounds active. No tenderness or masses. Liver span 7 cm in right midclavicular line; edge smooth, palpable 1 cm below right costal margin (RCM). Spleen not felt. No costovertebral angle tenderness (CVAT).

Genitalia: External genitalia without lesions. Mild cystocele at introitus on straining. Vaginal mucosa pink. Cervix pink, parous, and without discharge. Uterus anterior, midline, smooth, not enlarged. Adnexa not palpated due to obesity and poor relaxation. No cervical or adnexal tenderness. Pap smear taken. Rectovaginal wall intact.

Rectal: No external hemorrhoids, with tight sphincter tone, rectal vault without masses. Stool brown, negative for occult blood.

Extremities: Warm and without edema. Calves supple, nontender.

Peripheral vascular: Trace edema at both ankles. No varicosities in lower extremities. No stasis pigmentation or ulcers. Pulses (2+ = brisk, or normal):

	Radial	Femoral	Popliteal	Dorsalis Pedis	Posterior Tibial
RT	2+	2+	2+	2+	2+
LT	2+	2+	2+	2+	2+

Musculoskeletal: No joint deformities or swelling on inspection and palpation. Good range of motion in hands, wrists, elbows, shoulders, spine, hips, knees, ankles.

Neurologic: *Mental Status:* Alert and cooperative. Thought processes are coherent and insight is good. Oriented to person, place, and time. *Cranial nerves:* II to XII intact. *Motor:* Good muscle bulk and tone. *Strength:* 5/5 bilaterally in deltoids, biceps, triceps, hand grips, iliopsoas, hamstrings, quadriceps, tibialis anterior and gastrocnemius. *Cerebellar:* Rapid alternating movement (RAMs) and point-to-point movements intact. Gait stable, fluid. *Sensory:* Pinprick, light touch, position sense, vibration, and stereognosis intact. Romberg negative. *Reflexes:*



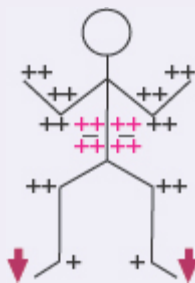

Assessment and Plan

MN is a 54-year-old salesclerk with a history of migraines since childhood presenting with chronic intermittent, progressive pulsatile headaches which are similar in nature to prior attacks and precipitated by current life stressors. The headaches are accompanied by nausea and vomiting. On examination has elevated blood pressure but otherwise a normal cardiovascular and nonfocal neurologic examination.

1. Headaches:

The differential diagnosis includes the following.

- a. Migraine headache is most likely as the patient has a history of migraine headaches and describes her current headaches as of a similar quality. The pulsatile quality, duration between 4 and 72 hours, associated nausea and vomiting and disability intensity all support this diagnosis, as does the normal neurologic examination.
- b. Tension headache is also a possibility as the headaches are bilateral, which is less common in migraine headaches. A 54-year-old woman with migraine headaches since childhood, with a throbbing vascular pattern and frequent nausea and vomiting. Headaches are associated with stress and relieved by sleep and cold compresses. There is no papilledema, and there are no motor or sensory deficits on the neurologic examination.
- c. Other dangerous conditions are less likely. There are no fever, stiff neck, or focal findings to suggest meningitis, and the lifelong recurrent pattern makes subarachnoid hemorrhage unlikely (usually described as “the worst headache of my life”). A normal neurologic and funduscopic examination make a space-occupying lesion such as tumor less likely as well.

Plan:

- Discuss features of migraine versus tension headaches with the patient. Also discuss warning signs that would prompt urgent re-evaluation.
- Discuss biofeedback and stress management.
- Advise patient to avoid caffeine, including coffee, colas, and other carbonated beverages.
- Start nonsteroidal anti-inflammatory drugs (NSAIDs) for headache, as needed.
- If needed next visit, begin prophylactic medication if headaches are occurring more than 2 days a week or 8 days a month.

2. Elevated blood pressure: Elevated systolic and diastolic blood pressure are noted.

The patient denies chest pain and shortness of breath and is not symptomatic at the time of the interview, making hypertensive urgency unlikely. Plan:

- Discuss standards for assessing blood pressure.
- Check a hemoglobin A_{1C} to assess for diabetes, which would impact the target blood pressure.
- Recheck blood pressure in 2 weeks.
- Discuss weight reduction and exercise programs (see #4).
- Reduce salt intake.

3. Cystocele with occasional stress incontinence: Cystocele on pelvic examination, probably related to bladder relaxation. Patient is perimenopausal. Incontinence reported with coughing, suggesting alteration in bladder neck anatomy. No dysuria, fever, flank pain. Not taking any contributing medications. Usually involves small amounts of urine, no dribbling, so doubt urge or overflow incontinence.

Plan:

- Explain cause of stress incontinence.
- Review urinalysis.
- Recommend Kegel exercises.
- Consider topical estrogen cream to vagina during next visit if no improvement.

4. Overweight: Patient 5'2", weighs 143 lb; BMI is ~26.

Plan:

- Explore diet history, ask patient to keep food intake diary.
- Explore motivation to lose weight, set target for weight loss by next visit.
- Schedule visit with dietitian.
- Discuss exercise program, specifically, walking 30 minutes most days a week.

5. Stress and Housing insecurity: Son-in-law with alcohol problem; daughter and grandchildren seeking refuge in patient's apartment, leading to tensions in these relationships. Patient also has financial constraints and describes spiritual duress with lack of social and spiritual support. Stress currently situational. No current evidence of depression (PHQ2 = 0).

Plan:

- Explore patient's views on strategies to cope with stress.
- Explore sources of support, including Al-Anon for daughter and financial counseling for patient. Refer to social work and discuss in interdisciplinary team meeting.
- Refer to chaplain to discuss spiritual support systems.
- Continue to monitor for possible signs of depression.

6. Occasional musculoskeletal low back pain: Usually with prolonged standing. No history of trauma or motor vehicle accident. Pain does not radiate; no tenderness or motor-sensory deficits on examination. Doubt disc or nerve root compression, trochanteric bursitis, sacroiliitis.

Plan:

- Review benefits of weight loss and exercises to strengthen low back muscles.

7. Tobacco misuse: 1 pack per day for 36 years. No signs of oral cancer on examination today. Seems pre-contemplative for smoking cessation in setting of multiple life stressors and progressive headaches.

Plan:

- Check peak flow or FEV₁/FVC on office spirometry to assess for obstructive lung disease.
- Discuss low-dose CT for lung cancer screening
- Pre-contemplative at this point, but offered ongoing support moving forward should she change her mind and provided information resources regarding nicotine replacement therapy and oral medications to review. Can re-address after improvement of life stressors and relief from headaches.

8. Murmur: A II/IV midsystolic murmur was appreciated on examination. Given its location in the aortic position and the patient's age this most likely represents aortic sclerosis or stenosis. The patient has no shortness of breath, chest pain or syncope to suggest severe aortic stenosis. Will monitor symptoms examination and consider a transthoracic echocardiogram if the murmur changes in intensity or if she develops any symptoms.

9. Health maintenance: Last Pap smear 2018; Mammogram, 2019; has never had a colonoscopy.

Plan:

- Referred for colonoscopy, prescribed prep medications and discussed use. Provided hand out with instructions and discussed using teach-back technique.
- Referred to dentist for oral cancer screening in light of smoking.
- Advise patient to move medications and caustic cleaning agents to locked cabinet above shoulder height. Urge patient to store handgun in a secured locked location, unloaded with trigger lock, and to store ammunition in a separate locked location.

REFERENCES

1. Athreya BH. *Handbook of Clinical Skills: A Practical Manual*. New Jersey: World Scientific; 2010.
2. Students TFotCSEoM. Recommendations for Clinical Skills Curricula for Undergraduate Medical Education. Association of American Medical Colleges. Available at <https://members.aamc.org/eweb/upload/Recommendations%20for%20Clinical%20Skills%20Curricula%202005.pdf>. Published 2005. Updated November 2005. Accessed March 29, 2019.
3. Fortin AV, Dwamena FC, Frankel RM, Smith RC. *Smith's Patient-Centered Interviewing: An Evidence-Based Method*; 2012.
4. Smith RC. An evidence-based infrastructure for patient-centered interviewing. In: Frankel RM, Quill TE, McDaniel SH, eds. *The Biopsychosocial Approach: Past, Present, and Future*. Rochester, NY: University of Rochester Press; 2003:148.
5. Kleinman A, Eisenberg L, Good B. Culture, illness, and care: clinical lessons from anthropologic and cross-cultural research. *Ann Intern Med*. 1978;88:251–258.
6. Mauksch L, Farber S, Greer HT. Design, dissemination, and evaluation of an advanced communication elective at seven U.S. medical schools. *Acad Med*. 2013;88:843–851.
7. Haidet P, Paterniti DA. “Building” a history rather than “taking” one: a perspective on information sharing during the medical interview. *Arch Intern Med*. 2003;163:1134–1140.
8. Stewart M. *Patient-Centered Medicine: Transforming the Clinical Method*. Abingdon, U.K.: Radcliffe Medical Press; 2003. Print.
9. Atlas SJ, Grant RW, Ferris TG, et al. Patient-physician connectedness and quality of primary care. *Ann Intern Med*. 2009;150:325–335.
10. Kurtz S, Silverman J, Benson J, et al. Marrying content and process in clinical method teaching: enhancing the Calgary-Cambridge guides. *Acad Med*. 2003;78(8):802–809.
11. Kurtz SM, Silverman J, Draper J, et al. *Teaching and Learning Communication Skills in Medicine*. Abingdon, Oxon, UK: Radcliffe Medical Press; 1998.
12. Kurtz SM, Silverman JD. The Calgary-Cambridge Referenced Observation Guides: an aid to defining the curriculum and organizing the teaching in communication training programmes. *Med Educ*. 1996;30(2):83–89.
13. Poel Kvd, Vanagt E, Schrimpf U, et al. *Communication Skills for Foreign and Mobile Medical Professionals*. Heidelberg; New York: Springer; 2013.
14. de Haes H, Bensing J. Endpoints in medical communication research, proposing a framework of functions and outcomes. *Patient Educ Couns*. 2009;74(3):287–294.
15. Tomsik PE, Witt AM, Raddock ML, et al. How well do physician and patient visit priorities align? *J Fam Pract*. 2014;63:E8–E13.
16. Suchman AL, Matthews DA. What makes the patient-doctor relationship therapeutic? Exploring the connexional dimension of medical care. *Ann Intern Med*. 1988;108:125–130.

17. Matthews DA, Suchman AL, Branch WT. Making “connexions”: enhancing the therapeutic potential of patient-clinician relationships. *Ann Intern Med.* 1993;118:973–977.
18. Larson EB, Yao X. Clinical empathy as emotional labor in the patient-physician relationship. *JAMA.* 2005;293:1100–1106.
19. Krasner MS, Epstein RM, Beckman H, et al. Association of an educational program in mindful communication with burnout, empathy, and attitudes among primary care physicians. *JAMA.* 2009;302:1284–1293.
20. Deutsch MB, Buchholz D. Electronic health records and transgender patients—practical recommendations for the collection of gender identity data. *J Gen Intern Med.* 2015;30(6):843–847.
21. Makoul G, Zick A, Green M. An evidence-based perspective on greetings in medical encounters. *Arch Intern Med.* 2007;167:1172–1176.
22. Meiri N, Ankri A, Hamad-Saied M, et al. The effect of medical clowning on reducing pain, crying, and anxiety in children aged 2–10 years old undergoing venous blood drawing—a randomized controlled study. *Eur J Pediatr.* 2016;175(3):373–379.
23. Meiri N, Ankri A, Ziadan F, et al. Assistance of medical clowns improves the physical examinations of children aged 2–6 years. *Isr Med Assoc J.* 2017;19(12):786–791.
24. Damm L, Leiss U, Habeler U, et al. Improving care through better communication: understanding the benefits. *J Pediatr.* 2015;166(5):1327–1328.
25. Drutz JE. The Pediatric Physical Examination: General Principles and Standard Measurements. UpToDate. Available at www.uptodate.com/contents/the-pediatric-physical-examination-general-principles-and-standard-measurements?search=pediatric%2Bphysical%2Bexam&source=search_result&selectedTitle=1~150&usage_type=default&display_rank=1. Published 2019.
26. Berlan ED, Bravender T. Confidentiality, consent, and caring for the adolescent patient. *Curr Opin Pediatr.* 2009;21(4):450–456.
27. Gilbert AL, Rickert VI, Aalsma MC. Clinical conversations about health: the impact of confidentiality in preventive adolescent care. *J Adolesc Health.* 2014;55(5):672–677.
28. Lewis Gilbert A, McCord AL, Ouyang F, et al. Characteristics associated with confidential consultation for adolescents in primary care. *J Pediatr.* 2018;199:79–84.e1.
29. World Health Organization. World Bank. *World Report on Disability*. Geneva, Switzerland: World Health Organization; 2011.
30. Kraus L, Lauer E, Coleman R, et al. *2017 Disability Statistics Annual Report*. Durham, NH: University of New Hampshire; 2018.
31. Friedman MR, Dodge B, Schick V, et al. From bias to bisexual health disparities: attitudes toward bisexual men and women in the United States. *LGBT Health.* 2014;1(4):309–318.
32. Polek CA, Hardie TL, Crowley EM. Lesbians’ disclosure of sexual orientation and satisfaction with care. *J Transcult Nurs.* 2008;19(3):243–249.
33. Durso LE, Meyer IH. Patterns and predictors of disclosure of sexual orientation to healthcare providers among lesbians, gay men, and bisexuals. *Sex Res Social Policy.* 2013;10(1):35–42.
34. Strutz KL, Herring AH, Halpern CT. Health disparities among young adult sexual minorities in the U.S. *Am J Prev Med.* 2015;48(1):76–88.

35. Ward BW, Dahlhamer JM, Galinsky AM, et al. Sexual orientation and health among U.S. adults: national health interview survey, 2013. *Natl Health Stat Reports*. 2014;(77):1–10.
36. Gates GJ. Demographics and LGBT health. *J Health Soc Behav*. 2013;54(1):72–74.
37. Ahmad F, Hogg-Johnson S, Stewart DE, et al. Computer-assisted screening for intimate partner violence and control: a randomized trial. *Ann Intern Med*. 2009;151:93–102.
38. Bureau USC. Same sex couples. 2013. U.S. Census Bureau. Available at <https://www.census.gov/topics/families/same-sex-couples.html>. Published 2013. Accessed March 29, 2019.
39. Institute of Medicine (U.S.). Committee on Lesbian Gay Bisexual and Transgender Health Issues and Research Gaps and Opportunities. *The Health of Lesbian, Gay, Bisexual, and Transgender People: Building a Foundation for Better Understanding*. Washington, DC: National Academies Press; 2011.
40. Tomczyk S, Bennett NM, Stoecker C, et al. Use of 13-valent pneumococcal conjugate vaccine and 23-valent pneumococcal polysaccharide vaccine among adults aged ≥ 65 years: recommendations of the Advisory Committee on Immunization Practices (ACIP). *MMWR Morb Mortal Wkly Rep*. 2014;63(37):822–825.
41. Prevention CfDCA. Lesbian and bisexual women. Centers for Disease Control and Prevention. Available at <http://www.cdc.gov/lgbthealth/women.htm>. Published 2014. Updated March 25, 2014. Accessed March 29, 2019.
42. James SE, Herman JL, Rankin S, et al. *The Report of the 2015 U.S. Transgender Survey*. Washington, DC: National Center for Transgender Equality; 2016.
43. Ventres W, Kooienga S, Vuckovic N, et al. Physicians, patients, and the electronic health record: an ethnographic analysis. *Ann Fam Med*. 2006;4:124–131.
44. Beckman HB, Frankel RM. The effect of physician behavior on the collection of data. *Ann Intern Med*. 1984;101:692–696.
45. Jackson JL, Passamonti M, Kroenke K. Outcome and impact of mental disorders in primary care at 5 years. *Psychosom Med*. 2007;69:270–276.
46. Lang F, Floyd MR, Beine KL. Clues to patients' explanations and concerns about their illnesses. A call for active listening. *Arch Fam Med*. 2000;9:222–227.
47. Communication: what do patients want and need? *J Oncol Pract*. 2008;4:249–253.
48. Pollak KI, Arnold RM, Jeffreys AS, et al. Oncologist communication about emotion during visits with patients with advanced cancer. *J Clin Oncol*. 2007;25:5748–5752.
49. Behforouz HL, Drain PK, Rhatigan JJ. Rethinking the social history. *N Engl J Med*. 2014;371:1277–1279.
50. Robbins JA, Bertakis KD, Helms LJ, et al. The influence of physician practice behaviors on patient satisfaction. *Fam Med*. 1993;25(1):17–20.
51. Quality AfHRA. Use the teach-back method: Tool #5. Available at <https://www-ahrq.gov/eresources.mssm.edu/professionals/quality-patient-safety/quality-resources/tools/literacy-toolkit/healthlittoolkit2-tool5.html>. Published 2015. Updated February 2015. Accessed March 30, 2019.
52. Kripalani S, Jackson AT, Schnipper JL, et al. Promoting effective transitions of care at hospital discharge: a review of key issues for hospitalists. *J Hosp Med*. 2007;2:314–323.

53. Kemp EC, Floyd MR, McCord-Duncan E, et al. Patients prefer the method of “tell back-collaborative inquiry” to assess understanding of medical information. *J Am Board Fam Med*. 2008;21:24–30.
54. Barry MJ, Edgman-Levitan S. Shared decision making—pinnacle of patient-centered care. *N Engl J Med*. 2012;366:780–781.
55. Elwyn G, Frosch D, Thomson R, et al. Shared decision making: a model for clinical practice. *J Gen Intern Med*. 2012;27:1361–1367.
56. Epstein RM. Mindful practice. *JAMA*. 1999;282:833–839.
57. Beach MC, Roter D, Korthuis PT, et al. A multicenter study of physician mindfulness and health care quality. *Ann Fam Med*. 2013;11:421–428.
58. Care CoUaERaEDiH. *Unequal Treatment: Confronting Racial and Ethnic Disparities in Health Care*; 2003.
59. Quality AfHRA. *2013 National Healthcare Disparities Report*. U.S. Department of Health and Human Services.
60. Lucyk K, McLaren L. Taking stock of the social determinants of health: A scoping review. *PLoS One*. 2017;12(5):e0177306.
61. Wilkinson RaM, Michael M. *The Solid Facts: Social Determinants of Health*. Copenhagen: Centre for Urban Health, World Health Organization; 2003.
62. Andermann A; CLEAR Collaboration. Taking action on the social determinants of health in clinical practice: a framework for health professionals. *CMAJ*. 2016;188(17–18):E474–E483.
63. FitzGerald C, Hurst S. Implicit bias in healthcare professionals: a systematic review. *BMC Med Ethics*. 2017;18(1):19.
64. United States. Congress. House, Committee on Government Reform. Subcommittee on Criminal Justice Drug Policy and Human Resources. *Racial disparities in health care: confronting unequal treatment: hearing before the Subcommittee on Criminal Justice, Drug Policy, and Human Resources of the Committee on Government Reform, House of Representatives, One Hundred Seventh Congress, second session, May 21, 2002*. Washington: U.S. G.P.O.: For sale by the Supt. of Docs., U.S. G.P.O. Congressional Sales Office; 2003.
65. Chapman EN, Kaatz A, Carnes M. Physicians and implicit bias: how doctors may unwittingly perpetuate health care disparities. *J Gen Intern Med*. 2013;28(11):1504–1510.
66. Gordon HS, Street RL Jr., Sharf BF, et al. Racial differences in doctors’ information-giving and patients’ participation. *Cancer*. 2006;107(6):1313–1320.
67. Penner LA, Blair IV, Albrecht TL, et al. Reducing racial health care disparities: a social psychological analysis. *Policy Insights Behav Brain Sci*. 2014;1(1):204–212.
68. Burgess DJ, Fu SS, van Ryn M. Why do providers contribute to disparities and what can be done about it? *J Gen Intern Med*. 2004;19(11):1154–1159.
69. Stone J, Moskowitz GB. Non-conscious bias in medical decision making: what can be done to reduce it? *Med Educ*. 2011;45(8):768–776.
70. van Ryn M, Burgess DJ, Dovidio JF, et al. The impact of racism on clinician cognition, behavior, and clinical decision making. *Du Bois Rev*. 2011;8(1):199–218.
71. Tervalon M, Murray-Garcia J. Cultural humility versus cultural competence: a critical distinction in defining physician training outcomes in multicultural education. *J Health Care Poor Underserved*.

1998;9(2):117–125.

72. Tervalon M. Components of culture in health for medical students' education. *Acad Med*. 2003;78:570–576.
73. Like RC. Educating clinicians about cultural competence and disparities in health and health care. *J Contin Educ Health Prof*. 2011;31:196–206.
74. Boutin-Foster C, Foster JC, Konopasek L. Viewpoint: physician, know thyself: the professional culture of medicine as a framework for teaching cultural competence. *Acad Med*. 2008;83:106–111.
75. Teal CR, Street RL. Critical elements of culturally competent communication in the medical encounter: a review and model. *Soc Sci Med*. 2009;68:533–543.
76. Smith WR, Betancourt JR, Wynia MK, et al. Recommendations for teaching about racial and ethnic disparities in health and health care. *Ann Intern Med*. 2007;147:654–665.
77. National Center for Cultural Competence (NCCC), Georgetown University Center for Child and Human Development (GUCCHD). *Embedding Cultural Diversity and Cultural and Linguistic Competence: A Guide for UCEDD Curricula and Training Activities*. Available at: <http://uceddelctraining.org/>. Accessed March 1, 2020.
78. Juarez JA, Marvel K, Brezinski KL, et al. Bridging the gap: a curriculum to teach residents cultural humility. *Fam Med*. 2006;38:97–102.
79. Labib MA, Abou-Al-Shaar H, Cavallo C. Minimally invasive cranial neurosurgery in the 21st century. *J Neurosurg Sci*. 2018;62(6):615–616.
80. Jacobs EA, Rolle I, Ferrans CE, et al. Understanding African Americans' views of the trustworthiness of physicians. *J Gen Intern Med*. 2006;21:642–647.
81. Masters C, Robinson D, Faulkner S, et al. Addressing biases in patient care with the 5rs of cultural humility, a clinician coaching tool. *J Gen Intern Med*. 2019;34(4):627–630.
82. Puchalski C, Ferrell B, Virani R, et al. Improving the quality of spiritual care as a dimension of palliative care: the report of the Consensus Conference. *J Palliat Med*. 2009;12(10):885–904.
83. Whitley R. Religious competence as cultural competence. *Transcult Psychiatry*. 2012;49(2):245–260.
84. Pew Research Center. More Americans now say they're spiritual but not religious. Available at <https://www.pewresearch.org/fact-tank/2017/09/06/more-americans-now-say-theyre-spiritual-but-not-religious/>. Published 2017, September 06. Accessed.
85. Oppenheimer M. When Some Turn to Church, Others Go to CrossFit. *The New York Times*. 2015, November 27.
86. Pew Research Center. Religious landscape study. Available at <https://www.pewforum.org/religious-landscape-study/>. Published 2019.
87. Idler EL. *Religion as a Social Determinant of Public Health*. Oxford University Press; 2014.
88. Fraser GE, Shavlik DJ. Ten years of life: is it a matter of choice? *Arch Intern Med*. 2001;161(13):1645–1652.
89. Pargament KI, Koenig HG, Tarakeshwar N, et al. Religious struggle as a predictor of mortality among medically ill elderly patients: A 2-year longitudinal study. *Arch Intern Med*. 2001;161(15):1881–1885.

90. Puchalski C, Romer AL. Taking a spiritual history allows clinicians to understand patients more fully. *J Palliat Med*. 2000;3(1):129–137.
91. Exline JJ, Rose E. Religious and spiritual struggles. *Handbook of the Psychology of Religion and Spirituality*. 2005;2:380–398.
92. Fitchett G, Risk JL. Screening for spiritual struggle. *J Pastoral Care Counsel*. 2009;63(1–2):4–1–12.
93. Appelbaum PS. Clinical practice. Assessment of patients' competence to consent to treatment. *N Engl J Med*. 2007;357(18):1834–1840.
94. Baker R, McCullough LB. What is the history of medical ethics? In: Baker R, McCullough LB, eds. *The Cambridge World History of Medical Ethics*. New York: Cambridge University Press; 2009:3–15.
95. McCullough LB. Contributions of ethical theory to pediatric ethics: pediatricians and parents as co-fiduciaries of pediatric patients. In: Miller G, ed. *Pediatric Bioethics*. New York: Cambridge University Press; 2010:11–21.
96. Mary E. Schloendorff v. The Society of the New York Hospital. In: Appeals NYCO, ed. *105 N.E. 92, 211 N.Y. 125* 1914.
97. White BD, Shelton WN, Rivais CJ. Were the “pioneer” clinical ethics consultants “outsiders”? For them, was “critical distance” that critical? *Am J Bioeth*. 2018;18(6):34–44.
98. Fox RC, Swazey JP. *Observing Bioethics*. New York: Oxford University Press; 2008.
99. Baker R. *Before Bioethics: A History of American Medical Ethics from the Colonial Period to the Bioethics Revolution*. New York: Oxford University Press; 2013.
100. Jonsen AR. *The Birth of Bioethics*. New York: Oxford University Press; 1998.
101. Sessums LL, Zembruska H, Jackson JL. Does this patient have medical decision-making capacity? *JAMA*. 2011;306:420–427.
102. Joint Centre for Bioethics—Aid To Capacity Evaluation (ACE). Available at <http://www.utoronto.ca/jcb/disclaimers/ace.htm>. Accessed March 1, 2020.
103. Force ACCUT. Core competencies for healthcare ethics consultation. *American Society for Bioethics and Humanities Glenview, IL*; 2011.
104. Shamoo AE, Resnik DB. *Responsible Conduct of Research*. 2nd ed. New York: Oxford University Press; 2009.
105. DeLamater JD, Myers DJ. *Social Psychology*. 7th ed. Belmont, CA: Wadsworth Cengage Learning; 2010.
106. Monteiro SM, Norman G. Diagnostic reasoning: where we've been, where we're going. *Teach Learn Med*. 2013;25 Suppl 1:S26–S32.
107. Ely JW, Graber ML, Croskerry P. Checklists to reduce diagnostic errors. *Acad Med*. 2011;86(3):307–313.
108. Reilly JB, Ogdie AR, Von Feldt JM, et al. Teaching about how doctors think: a longitudinal curriculum in cognitive bias and diagnostic error for residents. *BMJ Qual Saf*. 2013;22(12):1044–1050.
109. Dubeau CE, Voytovich AE, Rippey RM. Premature conclusions in the diagnosis of iron-deficiency anemia: cause and effect. *Med Decis Making*. 1986;6(3):169–173.

110. Kuhn GJ. Diagnostic errors. *Acad Emerg Med*. 2002;9(7):740–750.
111. Graber ML, Franklin N, Gordon R. Diagnostic error in internal medicine. *Arch Intern Med*. 2005;165(13):1493–1499.
112. Redelmeier DA. Improving patient care. The cognitive psychology of missed diagnoses. *Ann Intern Med*. 2005;142(2):115–120.
113. Berner ES, Graber ML. Overconfidence as a cause of diagnostic error in medicine. *Am J Med*. 2008;121(5 Suppl):S2–S23.
114. Newman-Toker DE, Pronovost PJ. Diagnostic errors—the next frontier for patient safety. *JAMA*. 2009;301(10):1060–1062.
115. Nurses NAoS. Electronic health records: An essential tool in keeping students healthy (Position Statement). Available at <https://www.nasn.org/advocacy/professional-practice-documents/position-statements/ps-electronic-health-records>. Published 2019. Accessed April 3, 2019.
116. Shachak A, Reis S. The impact of electronic medical records on patient-doctor communication during consultation: a narrative literature review. *J Eval Clin Pract*. 2009;15(4):641–649.
117. Heiman HL, Rasminsky S, Bierman JA, et al. Medical students' observations, practices, and attitudes regarding electronic health record documentation. *Teach Learn Med*. 2014;26(1):49–55.
118. Hammoud MM, Dalymple JL, Christner JG, et al. Medical student documentation in electronic health records: a collaborative statement from the Alliance for Clinical Education. *Teach Learn Med*. 2012;24(3):257–266.

CHAPTER 2

Interviewing, Communication, and Interpersonal Skills

The Bates' suite offers these additional resources to enhance learning and facilitate understanding of this chapter:

- *Bates' Pocket Guide to Physical Examination and History Taking*, 9th edition
- *Bates' Visual Guide to Physical Examination*
- thePoint online resources, for students and instructors:
<http://thepoint.lww.com>

You may have many reasons for choosing to enter the healthcare professions, but building effective and healing relationships is undoubtedly paramount.¹ This chapter describes the fundamental techniques of therapeutic interviewing, the timeless skills you will continually polish as you care for patients. These skills require practice and feedback from your teachers so that you can monitor your progress. Over time, you will learn to select the techniques best suited to the everchanging dynamics of human behavior in your patient relationships.

As discussed in [Chapter 1](#), the *interviewing process* during a clinical encounter is more than just a series of questions; it requires a highly refined sensitivity to the patient's feelings and behavioral cues ([Fig. 2-1](#)). This process generates a patient's story that is fluid and draws on various relational skills to respond effectively to patient cues, feelings, and concerns.² The previous chapter also emphasized that the skills required during this process are quite different from the *format of the health history*. The health history format provides an essential framework for organizing the patient's story into various categories pertinent to the patient's present, past,

and family health. The interview process and the health history format have distinct but complementary purposes. Keep these differences in mind as you learn the techniques of skilled interviewing in this chapter.

See Chapter 3, Health History, for the format of the health history, pp. 80–102.



FIGURE 2-1. The interviewing process using effective communication skills. (Used with permission from Shutterstock. By Monkey Business Images.)

Chapter Content Guide

- Skilled Interviewing Techniques
- Appropriate Verbal Communication
 - Use of Nonstigmatizing Language
- Appropriate Nonverbal Communication
 - Other Major Considerations
 - Broaching Sensitive Topics
 - Informed Consent
 - Working with Medical Interpreters
 - Advance Directives
 - Disclosing Serious News
 - Motivational Interviewing
 - Interprofessional Communication
- Challenging Patient Situations and Behaviors

- Maintaining Patient-Centeredness in Computerized Clinical Settings
- Learning Communication Skills from Standardized Patients

FUNDAMENTALS OF SKILLED INTERVIEWING

You may recall that the clinical encounter has a structure and sequence: *initiating the session, information gathering, the physical examination, explaining and planning, and closing the session.*^{3–5} In this section, we will highlight the global communication and interpersonal techniques that can be utilized across all stages of the clinical encounter (Box 2-1).

See Chapter 1, Approach to the Clinical Encounter for the discussion of the clinical encounter structure, p. 2.

Box 2-1. Skilled Interviewing Techniques

- Active or attentive listening
- Guided questioning
- Empathic responses
- Summarization
- Transitions
- Partnering
- Validation
- Empowering the patient
- Reassurance
- Appropriate verbal communication
- Appropriate nonverbal communication

Active or Attentive Listening

Active listening or *attentive listening* lies at the heart of the patient interview. It involves a number of different, specific skills that help facilitate, direct and structure your interaction with your patient. It means carefully attending to what the patient is communicating, connecting to the patient's emotional state, and using verbal and nonverbal skills to encourage

the patient to expand on his or her feelings and concerns. Active listening allows you to relate to those concerns at multiple levels of the patient's experience.⁶ This takes practice. It is easy to drift into thinking about your next question or possible diagnoses and lose your concentration on the patient's story. Focus on what the patient is telling you, both verbally and nonverbally. Sometimes one's body language tells a different story from one's words.

Guided Questioning

There are several ways to elicit more information without changing the flow of the patient's story. Your goal is to facilitate full communication, in the patient's own words, without interruption. Guided questions show your sustained interest in the patient's feelings and deepest disclosures (Box 2-2).⁷ They help you avoid questions that prestructure or even shut down the patient's responses. A series of "yes-no" questions makes the patient feel more restricted and passive, leading to significant loss of detail. Instead, use guided questioning to absorb the patient's full story.

Box 2-2. Techniques of Guided Questioning

- Moving from open-ended to focused questions
- Using questioning that elicits a graded response
- Asking a series of questions, one at a time
- Offering multiple choices for answers
- Clarifying what the patient means
- Encouraging with continuers
- Using echoing/repetition

Moving from Open-Ended to Focused Questions.

Your questions should flow from general to specific. Think about a cone, open at the top, then tapering to a focal point (Fig. 2-2). Start with the most general questions like, "How can I help?" or "What brings you in today?" Then move to still open, but more focused, questions like, "Can you tell me more about what happened when you took the medicine?" Then pose closed questions like, "Did the new medicine cause any problems?"

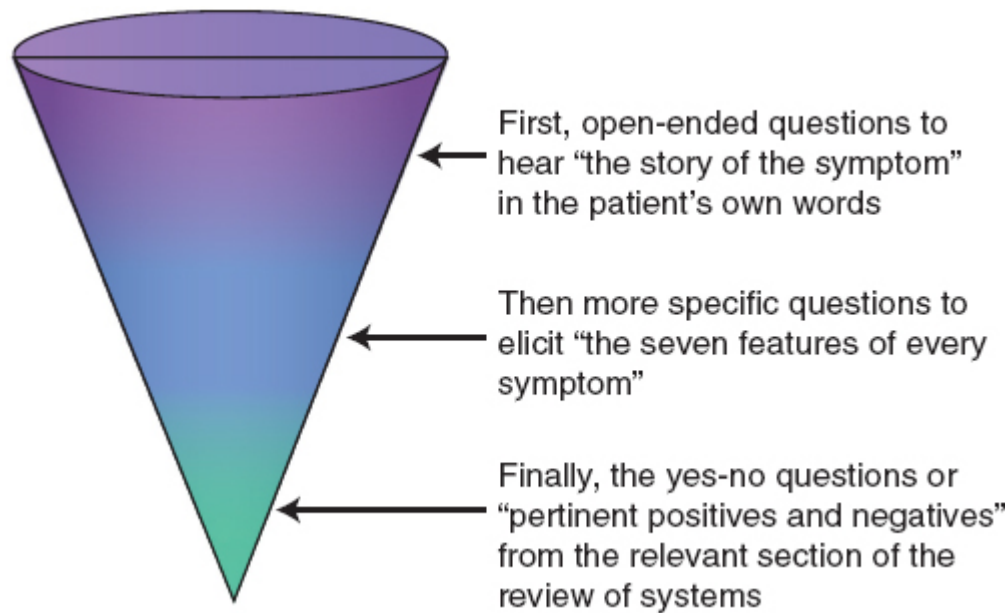

FIGURE 2-2. Guided questioning from open-ended to more focused questions.

Begin with a truly open-ended question that does not prefigure an answer. A possible sequence might be:

“Tell me about your chest discomfort.” (Pause)

“What else?” (Pause)

“Where did you feel it?” (Pause) “Show me.”

“Anywhere else?” (Pause) “Did it travel anywhere?” (Pause) “To which arm?”

Avoid *leading questions* that already contain an answer or suggested response like: “Has your pain been improving?” or “You don’t have any blood in your stools, do you?” If you ask, “Is your pain like a pressure?” and the patient answers yes, the patient’s response is truncated instead of including details about what he or she experienced. Adopt the more neutral “Please describe your pain.”

Questioning That Elicits a Graded Response.

Ask questions that require a graded response rather than a yes-no answer. “How many steps can you climb before you get short of breath?” is better than “Do you get short of breath climbing stairs?”

Asking a Series of Questions, One at a Time.

Be sure to ask one question at a time. “Any tuberculosis, diabetes, asthma, heart condition, or high blood pressure in the family?” may prompt “No” out of sheer confusion. Try “Do you have any of the following problems?” Be sure to pause and establish eye contact as you list each problem.

Offering Multiple Choices for Answers.

Sometimes, patients need help in describing their symptoms. To minimize bias, offer multiple-choice answers: “Which of the following words best describes your pain: aching, sharp, pressing, burning, shooting, or something else?” Almost any specific question can contrast two possible answers. “Do you bring up any phlegm with your cough, or is it dry?”

Clarifying What the Patient Means.

Sometimes the patient’s history is difficult to understand. It is better to acknowledge confusion than to act like the story makes sense. To understand what the patient means, you need to *request clarification*, as in “Tell me exactly what you mean by ‘the flu’” or “You said you were behaving just like your mother. What did you mean?” Taking time for clarification reassures the patient that you want to understand his or her story and builds your therapeutic relationship.

Encouraging with Continuers.

Without even speaking, you can use posture and gestures (nonverbal encouragements) or words (neutral utterances) to encourage the patient to say more. Pausing and nodding your head or remaining silent, yet attentive and relaxed, is a *cue for the patient to continue*. Leaning forward, making eye contact, and using phrases like “Uh-huh,” or “Go on,” or “I’m listening” all enhance the flow of the patient’s story.

See nonverbal communication on p. 52.

Echoing (Repetition).

Simply repeating the patient’s last words, or *echoing*, encourages the patient to elaborate on details and feelings. Echoing also demonstrates careful listening and a subtle connection with the patient by using the same words. For example:

Patient: “The pain got worse and began to spread.” (Pause)

Response: “Spread?” (Pause)

Patient: “Yes, it went to my shoulder and down my left arm to the fingers. It was so bad that I thought I was going to die.” (Pause)

Response: “Going to die?”

Patient: “Yes, it was just like the pain my father had when he had his heart attack, and I was afraid the same thing was happening to me.”

This reflective technique helped to reveal not only the location and severity of the pain but also its meaning to the patient. It did not bias the story or interrupt the patient’s train of thought.

Empathic Responses

Empathic responses are vital to patient rapport and healing.^{8,9} *Empathy* has been described as “the capacity to identify with the patient and feel the patient’s pain as your own, then respond in a supportive manner.”¹⁰ Empathy “requires a willingness to suffer some of the patient’s pain in the sharing of suffering that is vital to healing.”¹¹ As patients talk with you, they may convey, in their words or facial expressions, feelings they have not consciously acknowledged. These feelings are crucial to understanding their illnesses.

To express empathy, you must first recognize the patient’s feelings, then actively move toward and elicit emotional content.^{12,13} At first, exploring these feelings may make you feel uncomfortable, but your empathic responses will deepen mutual trust. When you sense unexpressed feelings from the patient’s face, voice, behavior or words, gently ask: “How do you feel about that?” or “That seems to trouble you, can you say more?”

Sometimes a patient’s response may not correspond to your initial assumptions. Responding to a patient that the death of a parent must be upsetting, when in fact the death relieved the patient of a heavy emotional burden, reflects your interpretation, not what the patient feels. Instead, you can ask: “You have lost your father. What has that been like for you?” It is better to ask the patient to expand or clarify a point than assume you understand. Empathy may also be nonverbal—placing your hand on the patient’s arm or offering tissues when the patient is crying. Unless you affirm

your concern, important dimensions of the patient's experience may go untapped.

Once the patient has shared these feelings, reply with understanding and acceptance. Your responses may be as simple as: "I cannot imagine how hard this must be for you" or "That sounds upsetting" or "You must be feeling sad." For a response to be empathic, it must convey that you feel what the patient is feeling.

Summarization

Giving a capsule summary of the patient's story during the course of the interview serves several purposes. It communicates that you have been listening carefully. It identifies what you know and what you don't know. "Now, let me make sure that I have the full story. You said you've had a cough for three days, that it's especially bad at night, and that you have started to bring up yellow phlegm. You have not had a fever or felt short of breath, but you do feel congested, with difficulty breathing through your nose." Following with an attentive pause or asking, "Anything else?" allows the patient to add other information and correct any misunderstandings.

You can use summarization at different points in the interview to structure the visit, especially at times of transition. This technique also allows you to organize your clinical reasoning and convey your thinking to the patient, making the relationship more collaborative. It also helps learners when they draw a blank on what to ask next.

Transitions

Patients may be apprehensive during a healthcare visit. To put them more at ease, tell them when you are changing directions during the interview. Just like signs along the highway, "*signposting*" transitions help prepare patients for what comes next. As you move through the history and on to the physical examination, orient the patient with brief transitional phrases like "Now I'd like to ask some questions about your past health." Make clear what the patient should expect or do next. "Before we move on to reviewing all your medications, was there anything else about past health problems?" "Now I

would like to examine you. I will step out for a few minutes. Please undress and put on this gown.”

Partnering

When building rapport with patients, express your commitment to an ongoing relationship. Make patients feel that no matter what happens, you will continue to provide their care. Even as a student, especially in a hospital setting, this support can make a big difference.

Validation

Another way to affirm the patient is to validate the legitimacy of his or her emotional experience. A patient caught in a car accident, even if uninjured, may still feel very distressed. Saying something like, “Your accident must have been terrifying. Car accidents are always unsettling because they remind us how vulnerable we are. Perhaps that explains why you still feel upset,” validates the patient’s response as legitimate and understandable.

Empowering the Patient

The clinician–patient relationship is inherently unequal. Your feelings of inexperience as a student predictably change over time as you grow in clinical experience. Patients, however, have many reasons to feel vulnerable. They may be in pain or worried about a symptom. They may feel overwhelmed by even scheduling a visit, a task you might take for granted. Differences of gender, ethnicity, race, or socioeconomic status contribute to the power asymmetry of the relationship. Ultimately, however, patients are responsible for their care.¹⁴ When you empower patients to ask questions, express their concerns, and probe your recommendations, they are most likely to adopt your advice, make lifestyle changes, or take medications as prescribed.¹²

Listed in [Box 2-3](#) are techniques for sharing power with your patients. Although many have already been discussed, reinforcing patients’ responsibility for their health is fundamental and worth summarizing here.

Box 2-3. Empowering the Patient: Techniques for Sharing Power

- Evoke the patient's perspective.
- Convey interest in the person, not just the problem.
- Follow the patient's leads.
- Elicit and validate emotional content.
- Share information with the patient, especially at transition points during the visit.
- Make your clinical reasoning transparent to the patient.
- Reveal the limits of your knowledge.

Reassurance

When patients are anxious or upset, it is tempting to provide reassurance like “Don’t worry. Everything is going to be all right.” Although this is common in social interactions, for clinicians, such comments may be premature and counterproductive. Depending on the actual situation, they may even be misleading and block further disclosure. The patient may sense that you are uncomfortable handling anxiety or fail to appreciate the depth of the distress.

The first step to effective reassurance is simply identifying and acknowledging the patient’s feelings. For example, you might say, “You seem upset today.” This promotes a sense of connection. Meaningful reassurance comes later after you have completed the interview, the physical examination, and perhaps some laboratory tests. At that point, you can explain what you think is happening and deal openly with any concerns. Reassurance is more appropriate when the patient feels that problems have been fully understood and are being addressed.

APPROPRIATE VERBAL COMMUNICATION

As a clinician, it is important that we are careful in *what* we say, but equally important we should also be cautious as to *how* we say things. The effectiveness of the clinical encounter rests on the use of appropriate language. This can also enhance patient rapport and lead to a satisfying clinician–patient relationship.

Use Understandable Language

Understandable language uses simple, recognizable and clear words. It is an essential communication technique for speaking to patients, regardless of their level of health literacy. It is critical to use short sentences and words and only communicate essential information. Simple words avoid the use of medical jargon, abbreviations or any complex words or phrases. Avoid saying “Does the pain radiate?” Simply say “Does the pain move anywhere?” If you catch yourself using medical jargon or complex words, apologize for it and explain it immediately to your patient using simpler, less complex words or phrases that the patient knows. Also use clear and concrete words or phrases, rather than vague ones such as “a little bit,” “common,” “possible,” “rare.” It is crucial to practice communicating to all patients with plain language, regardless of a person’s education, socioeconomic status or cultural background.

See discussion regarding Patients with Low Literacy and Low Health Literacy on p. 67.

Even when using plain language, your patients can still sometimes get overwhelmed when given too much information at once. Ideally, your patient encounters should focus on one to three key points, and you as the clinician should repeat the points often. One way to narrow in on the key message is with the “Ask Me Three” approach.¹⁵ This approach is intended to help patients become more active members of their healthcare team. It encourages patients to ask—and clinicians to answer—three main questions during each clinical encounter.

1. What is my main problem?
2. What do I need to do?
3. Why is it important for me to do this?

Modifying this approach to “Tell Them Three” can also help clinicians keep their message focused and simple. Another approach to make sure your patient understands you is the teach-back method.^{16,17} Again, keep in mind “teach back” is not a test of the patient’s knowledge but a test of how well you explained things in a manner your patient understands.

See [Chapter 1, Approach to the Clinical Encounter](#) for further discussion of the teach-back method, pp. 15–16.

Use Nonstigmatizing Language

On occasion, one may unintentionally use words or phrases during the clinical interview which could be perceived by the patient as dehumanizing, perpetuate stigma, and tend to marginalize rather than support them.¹⁸ The language we use to reference people should reflect their full identities and acknowledge their capacity to change and grow. Unintentionally stigmatizing language can distance and traumatize patients, create barriers to patients seeking help or accessing treatment, and perpetuate negative stereotypes.¹⁹ For example, avoid saying: “Do you still consider yourself a drug addict?” or “Are you wheelchair bound?” but instead say “Do you still consider yourself a person with an addiction to drugs?” or “Are you a person who uses a wheelchair daily?”

A step to avoid stigmatizing language includes the use of “*people-first*” language. For example, saying “*drug abuser*” can imply that the person is the problem. Instead, say “*person who uses drugs*” or “*person with a substance use disorder*” which suggests that the person might have a particular condition or chronic illness, but it does not define them completely.²⁰ See [Box 2-4](#).

Box 2-4. Examples of Stigmatizing and Corresponding Nonstigmatizing Language

What You Should AVOID Saying...	What You Should Say...
Ex-offender, thug, criminal, ex-felon, ex-con, convict, inmate, offender, felon, prisoner	Person who was/is incarcerated, formerly incarcerated person
Parolee, probationer	Person on parole, a person on probation
Drug abuser, addict, junkie	Person who uses/injects drugs, a person with an addiction
Schizophrenic, depressive	Person who has been diagnosed with schizophrenia or depression
AIDS or HIV patient, suffering from HIV, AIDS victim	Person living with HIV, a person living with AIDS

Prostitute, hooker, street walker	Sex worker, a person who is involved in transactional or survival sex
Rape victim	Sexual assault survivor, a rape survivor
The handicapped, the disabled	People with disabilities
Normal, healthy, whole or typical people	People without disabilities
Dwarf, a midget	Person of short stature, little person
Confined to a wheelchair; wheelchair bound	Person who uses a wheelchair or a mobility chair

Source: People First Language. Texas Council for Developmental Disabilities. Available at <http://www.tcdd.texas.gov/resources/people-first-language/>. Accessed March 30, 2019.

APPROPRIATE NONVERBAL COMMUNICATION

Just as you carefully observe the patient, the patient will be watching you. Consciously or not, you send messages through both your words and your behavior. Posture, gestures, eye contact, and tone of voice all convey the extent of your interest, attention, acceptance, and understanding (Fig. 2-3).

The skilled interviewer seems calm and unhurried, even when time is limited. Patients sense when you are preoccupied. It is essential to learn to focus and give the patient your full attention. Patients are also sensitive to any implied disapproval, embarrassment, impatience, or boredom and to behaviors that condescend, stereotype, criticize, or belittle. Professionalism requires equanimity and “unconditional positive regard” to nurture healing relationships.²¹



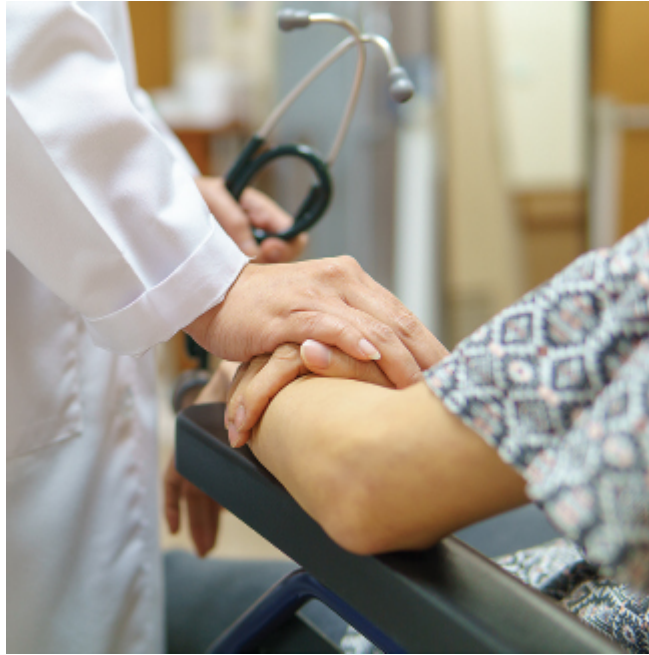

FIGURE 2-3. Nonverbal behaviors can convey empathy. (Used with permission from Shutterstock. By nuiza11.)

Both clinicians and patients continuously display nonverbal communication that provides vital clues to our underlying feelings. Being sensitive to nonverbal cues allows you to “read the patient” more effectively and send messages of your own. Pay close attention to eye contact, facial expression, posture, head position and movement such as shaking or nodding, interpersonal distance, and placement of the arms or legs—crossed, neutral, or open. Be aware that some forms of nonverbal communication are universal, but many are culturally bound.

Just as mirroring your posture shows the patient’s sense of connection, matching your position to the patient’s can transmit increased rapport. Moving closer or making physical contact like placing your hand on the patient’s shoulder can convey empathy and can help the patient gain control of upsetting feelings. In fact nonverbal behavior might be more important than verbal messages in the communication of empathy²² and serves as the primary vehicle for expressing emotions.²³ The first step to using this valuable technique is to notice nonverbal behaviors and bring them to a conscious level. See [Box 2-5](#).

Box 2-5. Forms of Nonverbal Communication

- Body orientation toward and physical proximity to patient^{*24}
- Gaze orientation (eye contact) toward patients^{*25,26}
- Head nodding with facial animation^{*27}
- Head nodding with gesture^{*28}
- Posture
- Tone and use of voice
- Use of silence
- Use of touch (*haptics*)

*Found in studies to be correlated with increasing patient rapport with clinician.

OTHER CONSIDERATIONS IN COMMUNICATION AND INTERPERSONAL SKILLS

Broaching Sensitive Topics

You will learn in the following chapters that clinicians talk with patients about many sensitive topics. These discussions can be awkward when you are inexperienced or assessing patients you do not know well. Even seasoned clinicians are inhibited by societal constraints when discussing certain subjects: abuse of alcohol or drugs, sexual practices, death and dying, financial concerns, racial and ethnic bias, domestic violence, psychiatric illness, physical deformity, bowel function, and others. Many of these topics trigger strong personal responses related to family, cultural, and societal values. Several basic principles can help guide your response to sensitive topics.

Look into strategies that help make you more comfortable when discussing sensitive areas ([Box 2-6](#)). These include reading about these topics in clinical and lay literature; talking with colleagues and teachers about your concerns; taking courses that help you explore your feelings and reactions; and ultimately, reflecting on your own life experience. Take advantage of all these resources. If possible, listen to experienced clinicians as they approach

these issues with patients, then practice similar techniques in your discussions. Over time, your level of comfort will grow and expand.

Box 2-6. Guidelines for Broaching Sensitive Topics²⁹

- The single most important rule is to be nonjudgmental. Your role is to learn from the patient and help the patient achieve better health. Acceptance is the best way to reach this goal.
- Explain why you need to know certain information. This makes patients less apprehensive. For example, say to patients, *“To help me take better care of you, I need to ask you some questions about your sexual health and practices.”*
- Find opening questions for sensitive topics and learn the specific kinds of information needed for your shared assessment and plan.
- Consciously acknowledge whatever discomfort you are feeling. Denying your discomfort may lead you to avoid the topic altogether.

Informed Consent

A patient’s consent to a procedure or treatment is more than simply signing a form. *Informed consent* is a communication process in which a clinician educates a patient about the risks, benefits, and alternatives of a given procedure or intervention.³⁰

The following are the required elements for documentation of the informed consent discussion:

- Nature of the procedure or treatment
- Risks and benefits of the procedure or treatment
- Reasonable alternatives
- Risks and benefits of alternatives
- Assessment of the patient’s understanding of the first four elements

Clinicians have a legal and ethical duty to follow the process of obtaining consent without leaving out any of the core elements.

Obtaining informed consent will vary from patient to patient. It will be obvious to you that each patient has their own set of circumstances which

will affect their ability to make informed decisions. Ensure that your patient has the *decisional capacity*. If not, then discuss with the person whom the patient has designated as the *healthcare proxy*. You must take into consideration all of the aspects of your patient's life and the best way to communicate with them. Use understandable language that is not condescending and avoid medical jargon. You may want to use the teach-back method to assess how well you explained the information to the patient. If possible, provide other sources of information for your patient to research on their own, such as a brochure, website, or video. Ask: "What questions do you have for me?" and remain available to answer any questions after the initial conversation. Every patient with decisional capacity has the right to consent or decline procedures or treatments after they have been properly informed.

See determination of decisional capacity in Chapter 1, Approach to the Clinical Encounter, pp. 25–26.

Working with a Medical Interpreter

A few words in the language that is most comfortable for your patient may enhance rapport, but they are no substitute for the full story. Even if you are fluent, you may miss important nuances in the meanings of certain words.³¹ Recruiting family members as translators is equally hazardous—it may violate confidentiality, and information may be incomplete, misleading, or harmful. Lengthy patient explanations may be telescoped into a few words, omitting significant details. The ideal interpreter is a "cultural navigator" who is neutral and trained in both languages and cultures.^{32,33} However, even trained interpreters may be unfamiliar with the various subcultures in many societies.

When you work with an interpreter, begin by establishing rapport and reviewing the information that will be most useful (Box 2-7). Ask the interpreter to translate everything, not to condense or summarize. Make your questions clear, short, and straightforward. Help the interpreter by outlining your goals for each segment of the history. After going over your plans, arrange the seating so that you have easy eye contact with the patient. Then speak directly to the patient, "How long have you been sick?" rather than

“How long has the patient been sick?” Having the interpreter sit close to the patient, or even behind you, keeps you from turning your head back and forth.

When available, bilingual written questionnaires are invaluable, especially for the review of systems. First, however, be sure that patients can read in their language; otherwise, ask the interpreter for help. In some clinical settings, use speakerphone translators, if available.

Box 2-7. Guidelines for Working with an Interpreter: “INTERPRET”

- | |
|--|
| I Introductions: Make sure to introduce all the individuals in the room. During the introduction, include information as to the roles individuals will play. |
| N Note Goals: Note the goals of the interview. What is the diagnosis? What will the treatment entail? Will there be any follow-up? |
| T Transparency: Let the patient know that everything said will be interpreted throughout the session. |
| E Ethics: Use qualified interpreters (not family members or children) when conducting an interview. Qualified interpreters allow the patient to maintain autonomy and make informed decisions about his or her care. |
| R Respect Beliefs: Patient with limited English proficiency (LEP) may have cultural beliefs that need to be taken into account as well. The interpreter may be able to serve as a cultural broker and help explain any cultural beliefs that may exist. |
| P Patient Focus: The patient should remain the focus of the encounter. Providers should interact with the patient and not the interpreter. Make sure to ask and address any questions the patient may have before ending the encounter. If you don't have trained interpreters on staff, the patient may not be able to call in with questions. |
| R Retain Control: It is vital as the provider that you remain in control of the interaction and not let the patient or the interpreter take over the conversation. |
| E Explain: Use simple language and short sentences when working with an interpreter. This will ensure that comparable words can be found in the second language and that all the information can be conveyed clearly. |
| T Thanks: Thank the interpreter and the patient for their time. On the chart, note that the patient needs an interpreter and who served as an interpreter this time. |

Source: Administration for Children and Families. U.S. Department of Health and Human Services. INTERPRET tool: working with interpreters in cultural settings. Available at https://www.acf.hhs.gov/sites/default/files/otip/hhs_clas_interpret_tool.pdf. Accessed March 30, 2019.

Interpreting by Telephone.

Telephonic interpreters are helpful for basic services, especially for rarely encountered languages and issues involving anonymity. Telephone interpreting is provided when an interpreter, who is usually based in a remote location, provides interpretation via telephone for two or more individuals who do not speak the same language. Both telephone interpreting and face-to-face interpreting have important roles in healthcare settings, but the two types of interpreting do not replace each other, and telephonic interpreters do not replace the need for on-site medical interpretation. A large amount of nonverbal information can be perceived through tone of voice, inflection, breathing patterns, hesitations, and other auditory input. Interpreters working via the telephone cannot perceive information that is transmitted visually, such as gestures and facial expressions.³⁴ Situations best suited for a face-to-face interpreter rather than the use of telephonic interpreter services include:

- Serious diagnoses or other bad news
- When the patient is hard-of-hearing
- Family meetings or group discussions
- Interaction requires visual elements
- Complicated or personal medical procedures or news

Advance Directives

In general, it is important to encourage any adult, but especially adults who are older or chronically ill, to have an *advance directive* and establish a *healthcare proxy* or *healthcare power of attorney* who can act as the patient's health decision maker. This part of the interview can be a "values history" that identifies what is important to the patient and makes life worth living, and when living would no longer be worthwhile. Ask how patients spend their time every day, what they enjoy, and what they look forward to. Make sure to clarify the meaning of statements like, "You said that you don't want to be a burden to your family. What exactly do you mean by that?" Ask, "I wonder if you have concerns about your illness? your pain? your preferences for treatment?" Provide the information requested and

demonstrate your commitment to support and coordinate the patient's care throughout the illness. Explore the patient's religious or spiritual beliefs so that you and the patient can make the most appropriate decisions about health care.

Dying patients rarely want to talk about their illnesses at each encounter, nor do they wish to confide in everyone they meet. If they wish to stay at a social level, respect their preferences. A smile, a touch, an inquiry about a family member, a comment on the day's events, or even gentle humor conveys your concern and responsiveness.

Clarifying the patient's wishes about treatment at the end of life is an important responsibility. Failing to facilitate end-of-life decision-making is widely viewed as a flaw in clinical care. The health status of the patient and the healthcare setting often determine what needs to be discussed. For patients who are terminally ill or frail and toward the end of life (prognosis is within a year), completion of a *Physician Orders for Life Sustaining Treatment (POLST)* form (also called *Medical Orders for Life-Sustaining Treatment [MOLST]*) is recommended.^{35,36} The POLST/MOLST form, which exists at various levels of implementation in the United States, is an actionable medical order form that tells others the patient's medical orders for life-sustaining treatment.³⁷ Completion of the form starts with conversations whereby the patient "discusses his or her values, beliefs, and goals for care, and the clinician presents the patient's diagnosis, prognosis, and treatment alternatives, including the benefits and burdens of life-sustaining treatment. Together they reach through a process of informed, shared decision making regarding desired treatment, based on the patient's values, beliefs, and goals for care."³⁵

For patients who are acutely ill and, in the hospital, discussions about how to respond to a cardiac or respiratory arrest are usually mandatory. Asking about *Do Not Resuscitate (DNR)* or *allow natural death status* is often difficult if you have not had a previous relationship with the patient or are unsure of the patient's understanding of the illness. The media give many patients an unrealistic view of the effectiveness of resuscitation. Explore, "What experiences have you had with the death of a close friend or relative?" "What do you know about cardiopulmonary resuscitation (CPR)?"

Educate patients about the likely success of CPR, especially if they are chronically ill or advanced in age. Assure them that relieving pain and taking care of their spiritual and physical needs will be a priority.

Disclosing Serious News

The complex task of disclosing serious news to patients such as illnesses with poor survival outcomes, disease recurrence or failure of treatments requires advanced communication skills. In addition to the verbal component of actually giving the serious news, it also requires responding to patients' emotional reactions, shared decision-making, the stress created by patients' expectations, the involvement of multiple family members, and how to provide hope despite a situation that is bleak.³⁸ The SPIKES protocol for disclosing serious news has been recommended to guide clinicians due to the complexity of these interactions that can often create serious communication issues. The 6-step protocol: **S**etting up the interview, assessing the patient's **P**erception, obtaining the patient's **I**nvitation, giving **K**nowledge and information to the patient, addressing the patient's **E**motions with empathic responses and **S**trategy and **S**ummary (Box 2-8).^{38,39}

Box 2-8. SPIKES: The Six-Step Protocol for Delivering Bad News

Steps	Information
1: S etting up the interview	Arrange for some privacy Involve significant others Sit down Make a connection with the patient Manage time constraints and interruptions <i>"Let me take a minute to make sure I've got what I need."</i>
2: Assessing the patient's P erception	The clinician uses open-ended questions to create a reasonably accurate picture of how the patient perceives the medical situation Examples: <i>"What thoughts have you had since the biopsy?" "What is your understanding of the reasons we did the MRI?"</i>
3: Obtaining the patient's I nvitation	Find out how much the patient wants to know. In any conversation about bad news the real issue is not "do you want to know?" but "at what level do you want to know?" <i>"If this turns out to be something serious are you the kind of person who likes to know exactly what's going on."</i>

4: Giving Knowledge and information to the patient	Present information based on the assessed level of patient's understanding, compliance, and wishes for disclosure. Start with a warning message (<i>"Unfortunately I've got some bad news to tell you" or "I'm sorry to tell you that..."</i>) Pause after sharing the primary information before proceeding further. Avoid jargon
5: Addressing the patient's Emotions with Empathic responses	Expect the patient's first response to be an emotion Be prepared to acknowledge the emotion explicitly. Examples: <i>"I can see how upsetting this is to you."</i> <i>"I can tell you weren't expecting to hear this."</i> <i>"I'm sorry to have to tell you this."</i> <i>"I was also hoping for a better result."</i>
6: Strategy and Summary	Ensure that the patient understands the information that has been provided first before discussing the next steps If they are prepared for such a discussion: Examples: <i>"Is there anything I could do to make this a little easier?"</i> <i>"I want you to be prepared for the next step. Can I explain..."</i>

Sources: Baile WF et al. *Oncologist*. 2000;5(4):302–311. VitalTalk. Serious News. Available at <https://www.vitaltalk.org/guides/serious-news/>. Accessed April 3, 2019.

Motivational Interviewing

Many of your patient visits will close with a discussion of behavior changes needed to optimize health or treat illness. These could include a change in diet, exercise habits, cessation of smoking or drinking, adherence to medication regimens, or self-management strategies, among others.⁴⁰ Motivational interviewing is a set of well-documented techniques that improve health outcomes, especially for patients with substance abuse.⁴¹ It encourages you to help your patients discover their interest in considering and making a change in their behaviors. Helpful reminders for clinicians regarding self-awareness of their attitudes, thoughts, and communication and interpersonal styles are suggested in [Box 2-9](#).

See [Table 2-1](#), [Motivational Interviewing: A Clinical Example](#), p. 71. For further discussion of motivational interviewing see [Chapter 6](#), [Health Maintenance and Screening](#), p. 168.

Box 2-9. Motivational Interviewing: Am I Doing This Right?

- Do I listen more than I talk?
Or am I talking more than I listen?

- Do I keep myself sensitive and open to this patient's issues, whatever they may be?
Or am I talking about what I think the problem is?
- Do I invite this patient to talk about and explore his/her own ideas for change?
Or am I jumping to conclusions and possible solutions?
- Do I encourage this person to talk about his/her reasons for not changing?
Or am I forcing him/her to talk only about change?
- Do I ask permission to give my feedback?
Or am I presuming that my ideas are what he/she really needs to hear?
- Do I reassure this patient that ambivalence to change is normal?
Or am I telling him/her to take action and push ahead for a solution?
- Do I help this patient identify successes and challenges from his/her past and relate them to present change efforts?
Or am I encouraging him/her to ignore or get stuck on old stories?
- Do I seek to understand this patient?
Or am I spending a lot of time trying to convince him/her to understand me and my ideas?
- Do I summarize for this patient what I am hearing?
Or am I just summarizing what I think?
- Do I value this patient's opinion more than my own?
Or am I giving more value to my viewpoint?
- Do I remind myself that this patient is capable of making his/her own choices?
Or am I assuming that he/she is not capable of making good choices?

Source: The Institute for Research, Education and Training in Addictions (IRETA). MI Reminder Card (Am I Doing This Right?) Available at <https://www.centerforebp.case.edu/client-files/pdf/miremindercard.pdf>. Accessed May 7, 2019.

Interprofessional Communication

As a trainee in the clinical environment, you will often find yourself caring for patients with other trainees and clinicians from various fields such as medicine, nursing, dentistry, advance practice nursing, social work, podiatry, and rehabilitation therapists (Fig. 2-4). Without a doubt, working as a team using effective communication is key in providing efficient, quality care that leads to excellence in patient outcomes.⁴² Collaboration between disciplines is also critical in minimizing the risk of errors in patient care.⁴³ However, many barriers can obstruct this team-based approach. These barriers include different skill sets, knowledge, and professional identities, lack of interprofessional cultural competence, perceived power differentials, and profession-centric role models.⁴⁴⁻⁴⁶ Mutual respect is essential for interprofessional communication because it helps facilitate a positive environment for setting shared goals, creating collaborative plans, making decisions, and sharing responsibilities.⁴⁷



FIGURE 2-4. Effective communication between disciplines is key to patient safety.
(Used with permission from Comstock/Faces of Healthcare.)

One of the frameworks to improve interprofessional communication and teamwork is the SBAR (Situation-**B**ackground-**A**ssessment-**R**ecommendation), a shared mental model which provides a clear, concise, and organized framework for communication between clinicians. This framework facilitates active listening ([Box 2-10](#)) and provides all interprofessional team members a constructive and standardized approach to openly discuss patient issues they may have especially around patient safety.⁴⁸

See [Table 2-2](#), SBAR Communication Form, p. 72.

Box 2-10. SBAR: A Tool to Facilitate Interprofessional Communication

SBAR	Examples
Situation	"I am...I am calling because..." "I have a patient who is..."
Background	"The patient was admitted on...because of..."
Assessment	"I think this patient is likely having a..."
Recommendation	"Let us transfer..." "Let us monitor and then..."

Source: Agency for Health Research and Quality (AHRQ). TeamSTEPPS. Available at <http://teamstepps.ahrq.gov/>. Accessed May 8, 2019.

CHALLENGING PATIENT SITUATIONS AND BEHAVIORS

- Silent
- Talkative
- With confusing narrative
- With altered state or cognition
- With emotional lability
- Angry or aggressive
- Flirtatious
- Discriminatory
- With hearing loss
- With low or impaired vision
- With limited intelligence
- Burdened by personal problems
- Nonadherent
- With low literacy
- With low health literacy
- With limited language proficiency
- With terminal illness or dying

As you spend time inviting patient stories, you will find that some patients are more difficult to interview than others. For some clinicians, a patient who is silent might seem complicated, for others, a patient who is more assertive. Being aware of your reactions helps develop your clinical skills. Your success in eliciting the history from different types of patients grows with experience, but takes into account your own stressors, such as fatigue, mood, and overwork. Self-care is also vital in caring for others. *Even if a patient is challenging, always remember the importance of listening to the patient and clarifying his or her concerns.*

Patient Who Is Silent

Novice interviewers often feel uncomfortable with periods of silence and try to keep the conversation going. Silence has many meanings. Patients fall silent to collect their thoughts, remember details, or decide if they can trust you with certain information. Periods of silence usually seem longer to the clinician than the patient. Be attentive and respectful and encourage the patient to continue when ready such as “You are quiet . . . What are you thinking about?” Watch the patient closely for nonverbal cues, such as difficulty controlling emotions. Being comfortable with periods of silence may be therapeutic, prompting the patient to reveal more profound feelings.

At times, silence may be the patient’s response to how you are asking questions. Are you asking too many short-answer questions in rapid succession? Have you offended the patient by showing disapproval or criticism? Have you failed to recognize an overwhelming symptom such as pain, nausea, or shortness of breath? If so, you may need to ask the patient directly, “You seem very quiet. Have I said something that has upset you?”

Patient Who Is Talkative

A patient who may be garrulous and rambling is also challenging. Faced with limited time to “get the whole story,” you may grow impatient, even exasperated. Although this problem has no perfect solution, several techniques are helpful. Give the patient free reign for the first 5 or 10 minutes, while listening carefully. Perhaps the patient simply needs a good listener and is expressing pent-up concerns, or enjoys telling stories. Does the patient seem obsessively detailed? Is the patient unduly anxious or

apprehensive? Is there a flight of ideas or a disorganized thought process that suggests a thought disorder?

Focus on what seems most important to the patient. Show your interest by asking questions in those areas. Interrupt only if necessary but be courteous. Learn to set limits when needed, since part of your task is structuring the interview to gain valuable information about the patient's health. A brief summary may help you change the subject yet validate any concerns. "Let me make sure that I understand. You have described many concerns. In particular, I heard about two different kinds of pain, one on your left side that goes into your groin and is fairly new, and one in your upper abdomen after you eat that you have had for months. Let's focus just on the side pain first. Can you tell me what it feels like?" Alternatively, you can ask the patient, "What is your number one concern today?"

See Summarization, p. 48.

Finally, avoid showing impatience. If time runs out, explain the need for a second visit and prepare the patient by setting a time limit. "I know we have much more to talk about. Can you come again next week? We will have a 30-minute visit then."

Patient with Confusing Narrative

Some patient stories are confusing and do not seem to make sense. Just as you develop a differential diagnosis from the symptoms of the Present Illness, keep several possibilities in mind as you assess why the story is confusing. It may be the patient's style, and by using your skills of guiding questions, clarification, and summarizing, you can put together a coherent story. Watch for an underlying issue; however, that is interfering with communication.

Some patients present a confusing array of *multiple symptoms*. They seem to have every symptom that you ask about, or "a positive review of systems." With these patients, focus on the context of the symptom, emphasizing the patient's perspective (see pp. 44–50), and guide the interview into a psychosocial assessment.

At other times, you may feel baffled and frustrated because the history is vague, and ideas are poorly connected and hard to follow. Even with careful wording, you cannot prompt clear answers to your questions. The patient may seem peculiar, distant, aloof, or inappropriate. Symptoms may seem bizarre: “My fingernails feel too heavy” or “My stomach knots up like a snake.” Perhaps there is a mental status change like psychosis or delirium, a mental illness such as schizophrenia, or a neurologic disorder. Consider an acute confusional state or delirium in acutely ill or intoxicated patients and dementia in the older adult patient. Their histories are inconsistent, and dates are hard to follow. Some may even confabulate to fill in the gaps in their memories.

If you suspect a psychiatric or neurologic disorder, gathering a detailed history can tire and frustrate both you and the patient. Shift to the mental status examination, focusing on the level of consciousness, orientation, memory, and capacity to understand. You can ease this transition by asking questions like “When was your last appointment at the clinic? Let’s see . . . that was about how long ago?” “Your address now is . . .? . . . and your phone number?” You can confirm these responses in the chart or ask permission to speak with family members or friends to obtain their perspectives.

Patient with Altered State or Cognition

Some patients cannot provide their own histories because of delirium, dementia, or mental health conditions. Others are unable to remember certain parts of the history, such as events related to a febrile illness or a seizure. Under these circumstances, you will need to obtain historical information from other sources such as family members or caregivers. Always seek the best-informed source. Apply the basic principles of interviewing to your conversations with relatives or friends. Find a private place to talk. Introduce yourself, state your purpose, inquire how they are feeling under the circumstances, and recognize and acknowledge their concerns. As you listen to their accounts, assess their credibility in light of the quality of their relationship with the patient. Establish how they know the patient. For example, when a child is brought in for health care, the accompanying adult may not be the parent, but just the most available person to accompany the

child to the visit. Remember that while you are gathering information about the history, you should not disclose information about the patient unless the informant is the healthcare proxy or has a durable power of attorney for health care, or you have permission from the patient. Some patients can provide a history but cannot make informed health care decisions. You then need to determine whether a patient has “decision-making capacity,” which is the ability to understand information related to health, weigh choices and their consequences, reason through the options, and communicate a choice.

See the discussion of capacity in Chapter 1, Approach to the Clinical Encounter, pp. 26–29.

Patient with Emotional Lability

Crying signals strong emotions, ranging from sadness to anger or frustration. Pausing, gentle probing, or responding with empathy gives the patient permission to cry. Usually crying is therapeutic, as is your quiet acceptance of the patient’s distress. Offer a tissue and wait for the patient to recover. Make a supportive remark like “I am glad you were able to express your feelings.” Most patients will soon compose themselves and resume their story. Crying makes many clinicians uncomfortable. If this is true for you, learn how to accept displays of emotion so you can support patients at these moving and significant times.

Patient Who Is Angry or Aggressive

Many patients have reasons to be angry: They are ill, they have suffered a loss, they have lost control of their health, or they feel overwhelmed by the healthcare system. They may direct this anger toward you. It is possible that their anger at you is justified . . . were you late for your appointment, inconsiderate, insensitive, or angry yourself? If so, acknowledge the situation and try to make amends. More often, however, patients displace their anger onto the clinician as a reflection of their frustration or pain.

Learn to accept angry feelings from patients without getting angry in return or retreating from the patient’s affect.⁴⁹ Avoid reinforcing criticism of other clinicians, the clinical setting, or the hospital, even if you feel sympathetic. You can validate patients’ feelings without agreeing with their reasons

(Fig. 2-5). “I understand that you felt frustrated by answering the same questions over and over. Repeating the same information to everyone on the team can seem unnecessary when you are sick.” After the patient has calmed down, help the patient to work through his or her angry feelings and move on to other concerns.



FIGURE 2-5. Validate the patient’s feelings. (Used with permission from Shutterstock. By Syda Productions.)

Some angry patients become overtly disruptive, belligerent, or out of control. Before approaching such patients, alert the security staff; ensuring a safe environment is one of your responsibilities. Stay calm and avoid being confrontational. Keep your posture relaxed and nonthreatening. At first, do not try to make disruptive patients lower their voices or stop threatening you or the staff. Listen carefully. Try to understand what they are saying. Once you have established rapport, gently suggest moving to a more private location.

Patient Who Is Flirtatious

Clinicians occasionally find themselves physically attracted to their patients. Similarly, patients may make sexual overtures or exhibit flirtatious behavior. The emotional and physical intimacy of the clinician–patient relationship can lend itself to these sexual feelings. If you become aware of such feelings, bring them to a conscious level to keep them from affecting your professional behavior. Denial can heighten the risk of responding inappropriately. *Any sexual contact or romantic relationship with patients is unethical; keep your*

relationship with the patient within professional bounds and seek help if you need it.^{50–53}

When patients are flirtatious, you may be tempted to ignore their behavior because you are not sure it happened, or you are just hoping it will go away. Calmly but firmly set clear limits that your relationship is professional, not personal. If necessary, leave the room and find a chaperone before you continue the visit. Think carefully about your own behavior. Has your clothing or demeanor been inappropriate? Have you been overly warm with the patient? It is your responsibility to evaluate and avoid sending any misleading signals to the patient.

Patient Who Is Discriminatory

When encountering racist-based or other discriminatory mistreatment by a patient, you may be conflicted about your course of action due to your duty to care for patients, your obligation as a clinician to your hospital or clinic, and your duty to take care of yourself. **Discriminatory patient behavior should be named and processed appropriately, since such interactions with patients can undermine one's resilience.** However, clinicians and especially trainees may be reluctant to discuss concerns regarding mistreatment and discrimination due to fear of being labeled as “overly sensitive” and nonempathetic. Furthermore, reporting a discriminatory interaction to a supervisor can be stressful and discourage reporting itself. The cumulative effect of unacknowledged discriminatory behaviors toward trainees and clinicians can lead to increased anxiety, avoidance of certain patients, and a change in career interests.⁵⁴ Developing a personal action plan when confronted with such patient behavior requires institutional support and the availability of supervisors identified as mentors, with whom you can debrief. Be familiar with the faculty education and programs at your institution for identifying, anticipating, and debriefing discriminatory patient encounters with medical trainees.

Strategies for addressing racist and discriminatory patient behavior against students and clinicians have been identified.⁵⁵

- First, you should *assess the illness acuity* of the patient. Is the encounter one of “high stakes” (e.g., does the patient need your assistance, do you

need to acquire certain information in order to treat the patient, or is the encounter being evaluated?)? Options include continuing care for your patient, reaching out to another team member for assistance, or removing yourself from the situation entirely. **You should be empowered to state your discomfort with continuing an encounter with a discriminatory patient to your supervisor.**

- Next, you can seek to *cultivate a therapeutic alliance* with your patient. If your plan is to continue caring for the patient, you should engage your patient by asking about their concerns. This is best done with the assistance of a supervising clinician. As a trainee, in the presence of a supervisor you are empowered to state, “I work as part of your medical team . . .” when engaging the patient. The patient’s discriminatory behavior may be due to the patient’s illness, underlying delirium, or lack of control. Acknowledging these factors does not make the behavior acceptable or easier to manage. A supervising clinician should *name the behavior* with the patient, “Are you discriminating against this trainee because of his/her skin color/gender/religion/other?”
- Finally, it is the role of your supervising clinician to *establish a supportive learning environment* for you on the clinical team. After such an encounter, you should receive additional training as to how and to whom to report further incidents, and come up with next steps or ideal responses, should you encounter further discrimination when caring for your patients.

Patient with Hearing Loss

According to the World Health Organization (WHO), >5% of the world’s population (466 million) has *disabling hearing loss* defined as hearing loss >40 dB in the better hearing ear in adults.⁵⁶ In the United States, approximately 10% of the population is deaf or hard of hearing. This population “is a heterogeneous group that includes persons who have varying degrees of hearing loss, use multiple languages, and belong to different cultures. Solutions to providing health care to one group from one population do not necessarily apply to other groups. Factors that must be considered with this population include the degree of hearing loss, age of onset of loss, preferred language, and psychological issues.”⁵⁷ Communication and trust

are particular challenges, and the risk of miscommunication is high.⁵⁸ Even hearing-impaired patients who use English may not follow standard English usage.

Find out the patient's preferred method of communication. [Learn whether the patient belonged to the deaf culture or the hearing culture when the hearing loss occurred relative to the development of speech and language as well as the kinds of schools the patient attended.](#) Review responses to written questionnaires. Patients may use American Sign Language (ASL), a unique language with its own syntax. These patients typically have a low English reading level and prefer having certified ASL interpreters present during their visits.⁵⁷ Other patients may use varying combinations of signs and speech. If working with an interpreter, adopt the principles identified earlier. Alternatively, time-consuming handwritten questions and answers may be the only solution.

Partial hearing deficits vary. If the patient has a hearing aid, find out if the patient is using it. Make sure it is working. For patients with unilateral hearing loss, sit on the hearing side. A person who is *hard of hearing* may not be aware of the problem, a situation you will have to address tactfully. Eliminate background noise from the television or hallway. Face patients who can read lips directly, in good light. Patients should put on their glasses to see cues that help them understand you. Speak at a normal volume and rate. Avoid letting your voice trail off at the ends of sentences, covering your mouth, or looking down at papers while speaking. Emphasize key points first. Even the best lip readers comprehend only a part of what you say, so asking them to “teach back” is essential. When closing, write out your instructions for them to take home.

Patient with Low or Impaired Vision

With patients who have low or impaired vision, shake hands to establish contact and explain who you are and why you are there. If the room is unfamiliar, orient the patient to the surroundings and report if anyone else is present. If helpful, adjust the light. Encourage visually impaired patients to wear glasses whenever possible. Spend more time on verbal explanations because postures and gestures are unseen.

Patient with Limited Intelligence

Patients of moderately limited intelligence can usually give adequate histories. If you suspect a disability, pay special attention to the patient's school record and ability to function independently. How far have such patients gone in school? If they didn't finish, why not? What kinds of courses have they taken? How did they do? Has any testing been done? Are they living alone? Do they need assistance with activities like transportation or shopping? Sexual history is equally important and often overlooked. Find out if the patient is sexually active and provide information about pregnancy or sexually transmitted infections (STIs) if needed.

If you are unsure about the patient's level of intelligence, transition to the mental status examination and assess simple calculations, vocabulary, memory, and abstract thinking. For patients with severe mental retardation, turn to family or caregivers for the history, but always show interest in the patient first. Establish rapport, make eye contact, and engage in simple conversation. As with children, avoid "talking down" or behavior that may be condescending. The patient, family members, caregivers, or friends demand your respect.

Patient Burdened by Personal Problems

Patients may ask you for advice about personal problems that fall outside the range of your clinical expertise. Should the patient quit a stressful job, for example, or move out of state? Instead of responding, ask about what alternatives that the patient has considered, related pros and cons, and others who have provided advice. Letting the patient talk through the problem with you is more therapeutic than giving your own opinions.

Patient Who Is Nonadherent

The term *adherence* is preferred over *compliance* because when a patient does not cooperate with suggested therapy, it is not fair to assume that the patient is always at fault. Studies show that several factors lead to patient nonadherence, including patient cognitive abilities, emotional status, socioeconomic conditions, cultural attitudes and beliefs as well as their disease condition, therapy, and systems of delivery of medical care.^{59,60}

Strategies for better adherence include the use of informational handouts; cues and reminders using e-mails or form letters; positive feedback to the patient; steps to minimize discomfort and inconvenience such as simplifying dosing schedule; disease monitoring to alter management; and obtaining counseling, if appropriate.⁶¹

Patient with Low Literacy

Before giving written instructions, assess the patient's *ability to read*. More than 14% of Americans, or 30 million people, are unable to read basic documents.⁶² Low literacy may explain why the patient has not taken medications or followed your recommendations.

To detect low literacy, you can ask about years completed in school, or “How is your reading?” You can ask “How comfortable are you with filling out health forms?” or check how well the patient reads written instructions. One rapid screen is to hand the patient a written text upside down—most patients will turn the page around immediately. Many patients are embarrassed about reading poorly. Be sensitive to their quandary, and do not confuse their degree of literacy with the level of intelligence. Explore the reasons for impaired literacy—language barriers, learning disorders, poor vision, or level of education.

Patient with Low Health Literacy

Research shows that *low health literacy*, affecting 80 million Americans, leads to poor health outcomes and impaired use of health services.⁶³ Health literacy goes beyond just reading. It includes the practical skills the patient needs to navigate the healthcare environment: print literacy, or the ability to interpret information in documents; numeracy, or the ability to use quantitative information for tasks like understanding food labels or adhering to medication regimens; and oral literacy, or the ability to speak and listen effectively.

Patient with Limited Language Proficiency

Nothing makes the importance of the history more evident than being unable to communicate with the patient, an increasingly common experience. In

2011, the Census Bureau reported that more than 60 million Americans speak a language other than English at home. Of these, more than 20% have limited English proficiency. Spanish is the primary non-English language, spoken by 37 million Americans.⁶⁴ These individuals are less likely to have regular primary or preventive care and more likely to experience dissatisfaction and adverse outcomes from clinical errors. Learning to work with qualified interpreters is essential for optimal outcomes and cost-effective care.^{65–69} Experts take this one step further, “If it isn’t culturally and linguistically appropriate, it isn’t health care.”⁷⁰

See *Working with a Medical Interpreter*, p. 54.

Patient with Terminal Illness or Who Is Dying

There is a growing and important emphasis in healthcare education on improving care for dying patients and their families (Fig. 2-6). Many studies have advanced our understanding of palliative care and set standards for quality care.^{71,72} Even as beginning students, working through your own feelings about death and dying and acquiring necessary skills to ensure excellent communication are essential, as you will come into contact with patients of all ages near the end of their lives.



FIGURE 2-6. Learn how to improve the care of dying patients. (Used with permission from Shutterstock. By [Photographieeu](https://www.shutterstock.com/user/Photographieeu).)

Studies show that clinicians are still not communicating effectively with patients and families about how to manage symptoms and their preferences for care. Clinician interventions that improve symptoms and avoid

hospitalization reduce grief and bereavement, improve outcomes and quality of care, reduce costs, and sometimes even prolong survival.^{72–74} For those facing death and their survivors, there are overlapping and sometimes prolonged phases of anticipatory grief and bereavement.⁷⁵ Kübler–Ross provided the classical description of the stages in our response to loss or the anticipatory grief of impending death: *denial and isolation, anger, bargaining, depression or sadness, and acceptance*.⁷⁶ These stages may occur sequentially or in any order or combination. Offer openings for patients and family members to talk about their feelings and ask questions. As defined by the WHO, your goal is “the prevention and relief of suffering by means of early identification and impeccable assessment and treatment of pain and other problems, physical, psychosocial, and spiritual.”⁷⁷

See discussion of advance directives on p. 56. For discussion of end-of-life decision making, grief, and bereavement, turn to Chapter 27, Older Adult, pp. 1140–1141.

BEING PATIENT-CENTERED IN COMPUTERIZED CLINICAL SETTINGS

One of the most ubiquitous changes in general clinical practice is the introduction of the electronic health record (EHR).⁷⁸ It has previously been argued that the presence of a computer during a clinical interview changes the dyadic patient–clinician interaction into a triadic interaction (Fig. 2-7).⁷⁹

As a novice, you may find it particularly challenging to engage patients at the same time you are trying to make the record accurate and compliant with information safety.⁸⁰ Potentially negative communication behaviors with EHR use include interrupted patient and clinician speech patterns, increased gaze shifts and episodes of multitasking, and low rates of sharing the computer screen with patients. However, effective EHR use has also been shown to facilitate the process of communication, clarification, and discussion as well as some potentially patient-centered communication behaviors (e.g., screen sharing, signposting, cessation of typing during sensitive discussions).⁸¹ Many studies describe strategies and techniques to help you maintain your rapport with your patients and minimize the negative

impact of the EHR on communication in computerized settings (Box 2-11).^{82,83}



FIGURE 2-7. Visually sharing EHR information using the screen with the patient.

Box 2-11. Strategies to Maintain Patient-Centeredness in Computerized Clinical Settings

- Review the patient's medical record before calling the patient in.
- Start the visit by asking about the patient's concerns and building rapport before turning to computer.
- Move the computer or change the patient's location to facilitate communication as you use the EHR (i.e., construct a clinician/patient/computer triangle) (see Fig. 2-7).⁸⁴
- Maintain your body orientation toward the patient; maintain consistent eye contact with the patient despite using the EHR.
- Talk while working on the computer to remain engaged with the patient and break long silences.
- Explain computer use (e.g., the purpose for using it) and describe your actions on the computer (e.g., describe what you are looking for); read out loud while typing.
- Visually or verbally share the screen and EHR information with the patient (see Fig. 2-7); involve the patient in building their chart.
- Separate communication with the patient from using the screen, especially when building rapport or discussing treatment options; verbalize or use gestures to indicate switches in attention between the patient and the computer.
- Use gaps in the interaction with the patient for computer work (e.g., when the patient is dressing up after a physical examination).
- Document the patient encounter in the patient's electronic health record after the visit.

Sources: Crampton NH et al. *J Am Med Inform Assoc.* 2016;23(3):654–665; Biagioli FE et al. *Acad Med.* 2017;92(1):87–91.

LEARNING COMMUNICATION SKILLS FROM STANDARDIZED PATIENTS

Sir William Osler famously said in 1905 that *“it is a safe rule to have no teaching without a patient for a text, and the best teaching is that taught by the patient himself.”*⁸⁵ Although clinical training has traditionally relied on patient contact, often alternative approaches to using “real” patients augment clinical learning for many reasons: patients with conditions required for learning who are unavailable, patients with unpredictable behavior, or patients in situations that may be inappropriate. The concept of standardized patients (SPs) for teaching, learning, and assessment is predicated on their reliable, repeatable portrayals of a broad range of clinical cases with predictable behaviors where students can practice skills in a safe learning environment.⁸⁶ In addition to providing examples for teaching and assessment, SPs can also be trained to assess a student’s performance and provide feedback.⁸⁷ They are of most value in training students in simple and complex communication skills (Box 2-12).^{88–90}

Box 2-12. Tips for Making the Most Out of Learning from Standardized Patients

Take the SP encounter seriously.	Although the standardized patient (SP) is an actor playing a made-up scenario, treat the SP as you would treat an actual patient. The goal of these encounters is to help you provide better patient care in the real world. The more you are able to see the SP in the scenario as a patient and a person, the more you will gain from the experience. SPs are dedicated to helping you become best clinician you can be, so respect their efforts.
Trust your “patient.”	SPs often work on case scenarios for hours or even days at a time. They are responsible for creating a backstory and practicing how they will answer questions in a standardized fashion. SPs are not attempting to obstruct you with their responses, but rather they are guiding you and helping you structure questions better and boost your critical thinking skills.
Ask specific questions.	The faculty at your training program want you to ask questions a particular way. As a result, your SP will often give vague answers when you ask general questions. Practice phrasing questions in a more specific manner before and during interviews. This will help you get through assessments faster and more efficiently.
Make your “patient”	Practice putting SPs at ease as you would with real patients. This will be helpful when you encounter real patients who may be embarrassed or

comfortable.	uncomfortable with the interview or examination. Ask the SP for permission if you need to move or lower their clothing, be gentle while performing examinations, and display kindness throughout the process.
Build a connection.	Patience, empathy, and the ability to connect with people are crucial for successful patient encounters. To interact with SPs more effectively, try to relax and be yourself. This encourages the SPs to open up and engage with you on a personal level during interviews, which leads to a more rewarding experience.
Keep your cool.	From time to time, SPs will test your ability to deal with challenging patient situations. For instance, they might act confused, suspicious, or even antagonistic; this behavior may make you feel stressed, anxious or confused. Learning to remain calm and keep your emotions under control, and being assertive rather than aggressive, will often defuse the situation.
Summarize the encounter.	In general, try wrapping up the interview with a quick summary of key points you discussed. It shows that you have attentively listened during the interview. It also allows the SP to fill in gaps or correct mistakes during your questioning.
Enjoy the experience.	It is important to enjoy these SP encounters. These exercises give you the chance to try new things in a safe and controlled setting. They offer a unique opportunity to learn from mistakes before you work with actual patients.

Source: Modified from: Brown E. Eight Tips for Standardized Patient Encounters. Available at <https://www.codeblueessays.com/standardized-patient/>. Accessed April 19, 2019.

Table 2-1. Motivational Interviewing: A Clinical Example

The typical psychiatric approach to this problem would be a combination of education and confrontation; the psychiatrist would explain the dangers of alcoholism to the patient and encourage her to seek treatment, handing her a list of alcohol treatment centers.

In contrast, the actual motivational interviewing (MI) conversation proceeded like this:

The police brought a 40-year-old woman to the psychiatric emergency room because while intoxicated she threatened to kill her partner and herself. She had no history of violence or of legal or psychiatric problems. When she became sober the next day, she reported calmly that she was an “alcoholic” and was not violent and had no intention of hurting herself. She wanted to be discharged.

Patient: I am an alcoholic and don’t want to change. I am not dangerous; just let me go home now.

Psychiatrist: OK, that’s what we’ll do. We can’t force you to change. Can I just ask you a few questions and then we’ll let you out of here?

MI: Respect for autonomy—the psychiatrist respects the individual’s right to change or not make a change; collaboration—the psychiatrist is equal to the patient in power and asks

permission for further inquiry.

Patient: OK.

Psychiatrist: I am interested in learning a little about your drinking. I understand you don't want to change. So, I am assuming that the alcohol is mostly a good thing in your life. I am wondering if there is anything not so good about the alcohol in your life?

MI: Elicit ambivalence.

Patient: Well, they said my liver is not so good anymore. It's going to fail if I don't stop drinking.

Psychiatrist: OK, so that sounds like one part of the drinking that is not so good.

MI: Explore ambivalence.

Patient: Right.

Psychiatrist: But it doesn't sound important enough to make you want to change. I'm guessing that you don't care so much whether your liver fails or not.

MI: Not at all sarcastic here; really respecting her autonomy.

Patient: Well, I can't live without a liver.

Psychiatrist: OK. Then it sounds like you don't care much whether you live or die.

MI: Again, not at all sarcastic; simply reflecting content and respecting autonomy.

Patient: No way! I love life!

Psychiatrist: Well, I'm not sure I understand then. On the one hand, you are very sure that you are not going to stop drinking, yet you also say you love life and don't want your liver to fail.

MI: Develop discrepancy. Elicit change talk.

Patient: Well, I know I'm going to have to cut down or stop sometime. This is just not the time.

Psychiatrist: OK. I hear what you are saying. You want to stop drinking at some point, to save your liver and save your life—it's just not the right time now.

MI: Listen, understand, express empathy, and reflect feelings; respect autonomy.

Patient: Right.

Psychiatrist: OK. Can I ask another question or two? If you do think you're going to stop at some point, I wonder what thoughts you've had about when and how you would like to stop drinking? Would you want or need any help if and when you decided to cut down or stop drinking?

MI: Open questions for understanding; encourage change talk.

Source: Cole S et al. *Focus IX*. 2011:42–52.

Table 2-2. SBAR: A Tool for Interprofessional Communication

SBAR: Situation-Background-Assessment-Recommendation

The SBAR (Situation-Background-Assessment-Recommendation) technique provides a framework for communication between members of the health care team about a patient's condition. SBAR is an easy-to-remember, concrete mechanism useful for framing any conversation, especially critical ones, requiring a clinician's immediate attention and action. It allows for an easy and focused way to set expectations for what will be communicated and how between members of the team, which is essential for developing teamwork and fostering a culture of patient safety.

This tool includes:

- SBAR Guidelines ("Guidelines for Communicating with Physicians Using the SBAR Process"): Explains in detail how to implement the SBAR technique
- SBAR Worksheet: A worksheet/script that a provider can use to organize information in preparation for communicating with a physician about a critically ill patient

Both the worksheet and the guidelines use the physician team member as the example; however, they can be adapted for use with all other health professionals.

Guidelines for Communicating with Physicians Using the SBAR Process

1) Use the following modalities according to physician preference, if known. Wait no longer than five minutes between attempts.

- Direct page (if known)
- Physician's Call Service
- During weekdays, the physician's office directly
- On weekends and after hours during the week, physician's home phone
- Cell phone

Before assuming that the physician you are attempting to reach is not responding, utilize all modalities. For emergent situations, use appropriate resident service as needed to ensure safe patient care. Start by defining the first and the last step in the process—so that everyone has a shared understanding of where the process you're working on begins and ends.

2) Prior to calling the physician, follow these steps:

- Have I seen and assessed the patient myself before calling?
- Has the situation been discussed with resource nurse or preceptor?
- Review the chart for appropriate physician to call.
- Know the admitting diagnosis and date of admission.
- Have I read the most recent MD progress notes and notes from the nurse who worked the shift ahead of me?
- Have available the following when speaking with the physician:
 - Patient's chart
 - List of current medications, allergies, IV fluids, and labs
 - Most recent vital signs
 - Reporting lab results: provide the date and time test was done and results of previous tests for comparison

– Code status

3) When calling the physician, follow the SBAR process:

(S) Situation: What is the situation you are calling about?

- Identify self, unit, patient, room number.
- Briefly state the problem, what is it, when it happened or started, and how severe.

(B) Background: Pertinent background information related to the situation could include the following:

- The admitting diagnosis and date of admission
- List of current medications, allergies, IV fluids, and labs
- Most recent vital signs
- Lab results: provide the date and time test was done and results of previous tests for comparison
- Other clinical information
- Code status

(A) Assessment: What is the nurse's assessment of the situation?

(R) Recommendation: What is the nurse's recommendation or what does he/she want?

Examples:

- Notification that patient has been admitted
- Patient needs to be seen now
- Order change

4) Document the change in the patient's condition and physician notification.

Example 1: SBAR Report to Physician about a Critical Situation

S Situation	Dr. Jones, this is Sharon Smith calling from the CCU. I have Mr. Holloway in Room 217, a 55-year-old man who looks pale and sweaty, feels confused and weak, and is complaining of chest pressure.
B Background	<ul style="list-style-type: none">■ He has a history of HTN.■ He was admitted for a GI bleed, received 2 units.■ His last crit two hours ago was 31.■ His vital signs are BP 90/50, pulse 120
A Assessment	I think he's got an active bleed and we can't rule out an MI, but we don't have a troponin or a recent H&H.
R Recommendation	I'd like to get an EKG and labs, and I need for you to evaluate him right away.

Source: Institute for Healthcare Improvement. SBAR Tool: Situation-Background-Assessment-Recommendation. Reprinted from www.IHI.org with permission of the Institute for Healthcare Improvement, ©2019.

REFERENCES

1. Matthews DA, Suchman AL, Branch WT Jr. Making “connexions”: enhancing the therapeutic potential of patient-clinician relationships. *Ann Intern Med.* 1993;118(12):973–977.
2. Haidet P. Jazz and the ‘art’ of medicine: improvisation in the medical encounter. *Ann Fam Med.* 2007;5:164–169.
3. Kurtz S, Silverman J, Benson J, et al. Marrying content and process in clinical method teaching: enhancing the Calgary-Cambridge guides. *Acad Med.* 2003;78(8):802–809.
4. Kurtz SM, Silverman J, Draper J, et al. *Teaching and Learning Communication Skills in Medicine.* Abingdon, Oxon, UK: Radcliffe Medical Press; 1998.
5. Kurtz SM, Silverman JD. The Calgary-Cambridge Referenced Observation Guides: an aid to defining the curriculum and organizing the teaching in communication training programmes. *Med Educ.* 1996;30(2):83–89.
6. Coulehan JL, Block ML. *The Medical Interview: Mastering Skills for Clinical Practice.* 5th ed. Philadelphia, PA: FA Davis; 2005.
7. Fortin AV, Dwamena F, Frankel R, et al. *Smith’s Patient-Centered Interviewing: An Evidence-Based Method.* 3rd ed. McGraw-Hill Education; 2012.
8. Halpern J. Empathy and patient-physician conflicts. *J Gen Intern Med.* 2007;22:696–700.
9. Halpern J. What is clinical empathy? *J Gen Intern Med.* 2003;18:670–674.
10. Buckman R, Tulskey JA, Rodin G. Empathic responses in clinical practice: intuition or tuition? *CMAJ.* 2011;183:569–571.
11. Egnew TR. Suffering, meaning, and healing: challenges of contemporary medicine. *Ann Fam Med.* 2009;7:170–175.
12. Batt-Rawden SA, Chisolm MS, Anton B, et al. Teaching empathy to medical students: an updated, systematic review. *Acad Med.* 2013;88:1171–1177.
13. Epner DE, Baile WF. Difficult conversations: teaching medical oncology trainees communication skills one hour at a time. *Acad Med.* 2014;89:578–584.
14. Lipkin MJ, Putnam SM, Lazare A, et al. *The Medical Interview: Clinical Care, Education, and Research.* Springer-Verlag; 1995.
15. Tervalon M, Murray-García J. Cultural humility versus cultural competence: a critical distinction in defining physician training outcomes in multicultural education. *J Health Care Poor Underserved.* 1998;9:117–125.
16. Kripalani S, Jackson AT, Schnipper JL, et al. Promoting effective transitions of care at hospital discharge: a review of key issues for hospitalists. *J Hosp Med.* 2007;2:314–323.
17. Kemp EC, Floyd MR, McCord-Duncan E, et al. Patients prefer the method of “tell back-collaborative inquiry” to assess understanding of medical information. *J Am Board Fam Med.* 2008;21:24–30.
18. Ashford RD, Brown AM, Curtis B. Substance use, recovery, and linguistics: the impact of word choice on explicit and implicit bias. *Drug Alcohol Depend.* 2018;189:131–138.

19. Kelly JF, Wakeman SE, Saitz R. Stop talking ‘dirty’: clinicians, language, and quality of care for the leading cause of preventable death in the United States. *Am J Med*. 2015;128(1):8–9.
20. Ashford RD, Brown AM, McDaniel J, et al. Biased labels: an experimental study of language and stigma among individuals in recovery and health professionals. *Subst Use Misuse*. 2019;54(8):1376–1384.
21. Makoul G, Zick A, Green M. An evidence-based perspective on greetings in medical encounters. *Arch Intern Med*. 2007;167:1172–1176.
22. Brugel S, Postma-Nilsenova M, Bates K. The link between perception of clinical empathy and nonverbal behavior: the effect of a doctor’s gaze and body orientation. *Patient Educ Couns*. 2015;98(10):1260–1265.
23. Graves JR, Robinson JD. Proxemic behavior as a function of inconsistent verbal and nonverbal messages. *J Couns Psychol*. 1976;23(4):333–338.
24. Buller DB, Street RL Jr. Physician-patient relationships. In: Feldman R, ed. *Applications of Nonverbal Behavior Theories and Research*. Hillsdale, NJ: Erlbaum; 1992:119–141.
25. van Dulmen AM, Verhaak PF, Bilo HJ. Shifts in doctor-patient communication during a series of outpatient consultations in non-insulin-dependent diabetes mellitus. *Patient Educ Couns*. 1997;30(3):227–237.
26. Verhaak PF. Detection of psychologic complaints by general practitioners. *Med Care*. 1988;26(10):1009–1020.
27. Duggan AP, Bradshaw YS, Swergold N, et al. When rapport building extends beyond affiliation: communication overaccommodation toward patients with disabilities. *Perm J*. 2011;15(2):23–30.
28. Weinberger M, Greene JY, Mamlin JJ. The impact of clinical encounter events on patient and physician satisfaction. *Soc Sci Med E*. 1981;15(3):239–244.
29. Van de Poel K, Vanagt E, Schrimpf U, et al. *Communication Skills for Foreign and Mobile Medical Professionals*. Heidelberg; New York: Springer; 2013.
30. Gossman W, Thornton I, Hipskind JE. *Informed Consent*. Treasure Island, FL: StatPearls Publishing, 2019. Available at <https://www.ncbi.nlm.nih.gov/books/NBK430827/>. Published 2019. Updated January 19, 2019. Accessed April 30, 2019.
31. Brady AK. Medical Spanish. *Ann Intern Med*. 2010;152:127–128.
32. Gregg J, Saha S. Communicative competence: a framework for understanding language barriers in health care. *J Gen Intern Med*. 2007;22 Suppl 2:368–370.
33. Saha S, Fernandez A. Language barriers in health care. *J Gen Intern Med*. 2007;22:281–282.
34. Eissa M, Patel AA, Farag S, et al. Awareness and attitude of university students about screening and testing for hemoglobinopathies: case study of the Aseer Region, Saudi Arabia. *Hemoglobin*. 2018;42(4):264–268.
35. Program NP. National POLST Paradigm Overview. Available from <https://polst.org/wp-content/uploads/2020/03/2020.02.28-POLST-Handout.pdf>. Accessed April 30, 2019.
36. Moss AH, Ganjoo J, Sharma S, et al. Utility of the “surprise” question to identify dialysis patients with high mortality. *Clin J Am Soc Nephrol*. 2008;3(5):1379–1384.
37. MOLST. General instructions for the legal requirements checklists for adult patients and glossary. Available from

https://www.health.ny.gov/professionals/patients/patient_rights/molst/docs/general_instructions_and_glossary.pdf. Published 2018. Updated December 2018. Accessed April 30, 2019.

38. Baile WF, Buckman R, Lenzi R, et al. SPIKES—A six-step protocol for delivering bad news: application to the patient with cancer. *Oncologist*. 2000;5(4):302–311.
39. Rosenzweig MQ. Breaking bad news: a guide for effective and empathetic communication. *Nurse Pract*. 2012;37(2):1–4.
40. Rollnick S, Butler CC, Kinnersley P, et al. Motivational interviewing. *BMJ*. 2010;340:c1900.
41. Cole S, Bogenschutz M, Hungerford D. Motivational interviewing and psychiatry: use in addiction treatment, risky drinking and routine practice. *FOCUS*. 2011;9:42–54.
42. Scotten M, Manos EL, Malicoat A, et al. Minding the gap: interprofessional communication during inpatient and post discharge chasm care. *Patient Educ Couns*. 2015;98(7):895–900.
43. Edwards S, Siassakos D. Training teams and leaders to reduce resuscitation errors and improve patient outcome. *Resuscitation*. 2012;83(1):13–15.
44. Pecukonis E, Doyle O, Bliss DL. Reducing barriers to interprofessional training: promoting interprofessional cultural competence. *J Interprof Care*. 2008;22(4):417–428.
45. Whitehead C. The doctor dilemma in interprofessional education and care: how and why will physicians collaborate? *Med Educ*. 2007;41(10):1010–1016.
46. Gilbert JH. Interprofessional learning and higher education structural barriers. *J Interprof Care*. 2005;19 Suppl 1:87–106.
47. Authority WRH. Competency 5: Interprofessional communication. Available from <http://www.wrha.mb.ca/professionals/collaborativecare/files/Competencies-5.pdf>. Updated August 16, 2018. Accessed May 7, 2019.
48. (AHRQ) AfHRaQ. TeamSTEPPS. Available from <http://teamstepps.ahrq.gov/>. Accessed May 8, 2019.
49. Markowitz JC, Milrod BL. The importance of responding to negative affect in psychotherapies. *Am J Psychiatry*. 2011;168:124–128.
50. Committee on Ethics, American College of Obstetricians and Gynecologists. ACOG Committee Opinion No. 373: Sexual misconduct. *Obstet Gynecol*. 2007;110:441–444.
51. Nadelson C, Notman MT. Boundaries in the doctor-patient relationship. *Theor Med Bioeth*. 2002;23:191–201.
52. Gabbard GO, Nadelson C. Professional boundaries in the physician-patient relationship. *JAMA*. 1995;273:1445–1449.
53. Sexual misconduct in the practice of medicine. Council on Ethical and Judicial Affairs, American Medical Association. *JAMA*. 1991;266:2741–2745.
54. Dvir Y, Moniwa E, Crisp-Han H, et al. Survey of threats and assaults by patients on psychiatry residents. *Acad Psychiatry*. 2012;36(1):39–42.
55. Whitgob EE, Blankenburg RL, Bogetz AL. The discriminatory patient and family: strategies to address discrimination towards trainees. *Acad Med*. 2016;91(11 Association of American Medical Colleges Learn Serve Lead: Proceedings of the 55th Annual Research in Medical Education Sessions):S64–S69.

56. Organization WH. Deafness and hearing loss. Available from <https://www.who.int/news-room/fact-sheets/detail/deafness-and-hearing-loss>. Published 2019. Updated March 20, 2019. Accessed April 30, 2019.
57. Meador HE, Zazove P. Health care interactions with deaf culture. *J Am Board Fam Pract*. 2005;18:218–222.
58. Barnett S, Klein JD, Pollard RQ, et al. Community participatory research with deaf sign language users to identify health inequities. *Am J Public Health*. 2011;101:2235–2238.
59. Jin J, Sklar GE, Min Sen Oh V, et al. Factors affecting therapeutic compliance: a review from the patient's perspective. *Ther Clin Risk Manag*. 2008;4(1):269–286.
60. Vermeire E, Hearnshaw H, Van Royen P, et al. Patient adherence to treatment: three decades of research. A comprehensive review. *J Clin Pharm Ther*. 2001;26(5):331–342.
61. Athreya BH. *Handbook of Clinical Skills: A Practical Manual*. New Jersey: World Scientific; 2010.
62. National Center for Education Statistics (NCES). *Health Literacy of America's Adults: Results of the National Assessment of Adult Literacy (NAAL)*. 2003. Available at <https://nces.ed.gov/naal/multimedia.asp>. Accessed March 1, 2020.
63. Berkman ND, Sheridan SL, Donahue KE, et al. Low health literacy and health outcomes: an updated systematic review. *Ann Intern Med*. 2011;155:97–107.
64. Ryan C. *Language Use in the United States: 2011. American Community Survey Reports*. United States Census Bureau; 2013.
65. Karliner LS, Jacobs EA, Chen AH, et al. Do professional interpreters improve clinical care for patients with limited English proficiency? A systematic review of the literature. *Health Serv Res*. 2007;42:727–754.
66. Thompson DA, Hernandez RG, Cowden JD, et al. Caring for patients with limited English proficiency. *Acad Med*. 2013;88:1485–1492.
67. Schyve PM. Language differences as a barrier to quality and safety in health care: The Joint Commission perspective. *J Gen Intern Med*. 2007;22 Suppl 2:360–361.
68. Jacobs EA, Sadowski LS, Rathouz PJ. The impact of an enhanced interpreter service intervention on hospital costs and patient satisfaction. *J Gen Intern Med*. 2007;22 Suppl 2:306–311.
69. Hardt E, Jacobs EA, Chen A. Insights into the problems that language barriers may pose for the medical interview. *J Gen Intern Med*. 2006;21:1357–1358.
70. Office of Minority Health DoHaHS. Think Cultural Health. *CLAS Standards, Communication Tools*.
71. Care NCPfQP. Clinical practice guidelines for quality palliative care, 4th edition. 2013.
72. Dy SM, Aslakson R, Wilson RF, et al. Closing the quality gap: revisiting the state of the science (vol. 8: improving health care and palliative care for advanced and serious illness). *Evid Rep Technol Assess (Full Rep)*. 2012;(208.8):1–249.
73. Bakitas M, Lyons KD, Hegel MT, et al. Effects of a palliative care intervention on clinical outcomes in patients with advanced cancer: the Project ENABLE II randomized controlled trial. *JAMA*. 2009;302:741–749.
74. Casarett D, Pickard A, Bailey FA, et al. Do palliative consultations improve patient outcomes? *J Am Geriatr Soc*. 2008;56:593–599.

75. Maciejewski PK, Zhang B, Block SD, et al. An empirical examination of the stage theory of grief. *JAMA*. 2007;297:716–723.
76. Kübler-Ross E. *On Death and Dying*. New York: Scribner Classics; 1997.
77. WHO. *WHO Definition of Palliative Care*. Available at <https://www.who.int/cancer/palliative/definition/en/>. Accessed March 1, 2020.
78. Swinglehurst D, Roberts C, Greenhalgh T. Opening up the ‘black box’ of the electronic patient record: a linguistic ethnographic study in general practice. *Commun Med*. 2011;8(1):3–15.
79. Margalit RS, Roter D, Dunevant MA, et al. Electronic medical record use and physician-patient communication: an observational study of Israeli primary care encounters. *Patient Educ Couns*. 2006;61(1):134–141.
80. Biagioli FE, Elliot DL, Palmer RT, et al. The electronic health record objective structured clinical examination: assessing student competency in patient interactions while using the electronic health record. *Acad Med*. 2017;92(1):87–91.
81. Alkureishi MA, Lee WW, Lyons M, et al. Impact of electronic medical record use on the patient-doctor relationship and communication: a systematic review. *J Gen Intern Med*. 2016;31(5):548–560.
82. Crampton NH, Reis S, Shachak A. Computers in the clinical encounter: a scoping review and thematic analysis. *J Am Med Inform Assoc*. 2016;23(3):654–665.
83. LoSasso AA, Lamberton CE, Sammon M, et al. Enhancing student empathetic engagement, history-taking, and communication skills during electronic medical record use in patient care. *Acad Med*. 2017;92(7):1022–1027.
84. Morrow JB, Dobbie AE, Jenkins C, et al. First-year medical students can demonstrate EHR-specific communication skills: a control-group study. *Fam Med*. 2009;41(1):28–33.
85. Berlan ED, Bravender T. Confidentiality, consent, and caring for the adolescent patient. *Curr Opin Pediatr*. 2009;21(4):450–456.
86. Ker JS, Dowie A, Dowell J, et al. Twelve tips for developing and maintaining a simulated patient bank. *Med Teach*. 2005;27(1):4–9.
87. Cleland JA, Abe K, Rethans JJ. The use of simulated patients in medical education: AMEE Guide No 42. *Med Teach*. 2009;31(6):477–486.
88. Haist SA, Wilson JF, Pursley HG, et al. Domestic violence: increasing knowledge and improving skills with a four-hour workshop using standardized patients. *Acad Med*. 2003;78(10 Suppl):S24–S26.
89. Haist SA, Griffith IC, Hoellein AR, et al. Improving students’ sexual history inquiry and HIV counseling with an interactive workshop using standardized patients. *J Gen Intern Med*. 2004;19(5 Pt 2):549–553.
90. Halbach JL, Sullivan L. To err is human 5 years later. *JAMA*. 2005;294(14):1758–1759; author reply 1759.

CHAPTER 3

Health History

The Bates' suite offers these additional resources to enhance learning and facilitate understanding of this chapter:

- *Bates' Pocket Guide to Physical Examination and History Taking*, 9th edition
- *Bates' Visual Guide to Physical Examination*
- thePoint online resources, for students and instructors:
<http://thepoint.lww.com>

HEALTH HISTORY

The clinical interview in a patient encounter is a conversation with a purpose, undertaken with a set of goals and priorities (Fig. 3-1).¹ In Chapter 1, Approach to the Clinical Encounter, we discussed how each stage of the clinical encounter has a corresponding purpose and unfolds in a logical sequence.²⁻⁴ Then in Chapter 2, Interviewing, Communication, and Interpersonal Skills, we focused on describing the fundamental communication and interpersonal techniques you can use throughout the interview to achieve therapeutic alliance with the patient (the *process*, or flow of the patient's history). In this chapter, we will focus on how to structure the *content*, starting with the *format of the health history*. This is the important framework for organizing the patient's story into various categories pertinent to the patient's present, past, and family health. By knowing the content and relevance of the different components of the comprehensive health history, you are able to select the elements most pertinent to the visit and shared goals for the patient's health.



FIGURE 3-1. The clinical interview is a conversation with a purpose. (Used with permission from Shutterstock. By StockLite.)

It is intentional that we have introduced you to the process for eliciting historical information before focusing on the specific information you need to gather in the clinical encounter. Often, especially for a novice student, pursuing specific information about the patient's symptoms, from the presenting complaint to the wider circle of the patient's social and occupational history, leads to sacrificing the relational skills that respond effectively to patient cues, feelings, and concerns.⁵ So be mindful of keeping your interview patient-centered as you learn and practice obtaining the information related to the format of the health history.

See Chapter 4, Physical Examination, for the *format of the physical examination*, pp. 113–114 and in the regional examination chapters.

Chapter Content Guide

- Scope of Patient Assessment
- Components of the Adult Health History
- Structuring the History of Present Illness
- Structuring the Social History including:
 - Sexual orientation and gender identity
 - Alcohol use
 - Tobacco use

- Illicit or recreational drugs
- Sexual practices
- Spirituality
- Recording Your Findings
- Modification of the Interview for Various Clinical Settings

Different Kinds of Health Histories

The scope and detail of the history depends on the patient's needs and concerns, your goals for the encounter, and the clinical setting (inpatient or outpatient, the amount of time available, primary care or subspecialty).

- For new patients, in most settings, you will do a *comprehensive health history*.
- For patients seeking care for specific concerns, for example, cough or painful urination, a more limited interview tailored to that specific problem may be indicated; this is sometimes known as a *focused or problem-oriented history*.
- For patients seeking care for ongoing or chronic problems, focusing on the patient's self-management, response to treatment, functional capacity, and quality of life is most appropriate.⁶
- Patients frequently schedule health maintenance visits with the more focused goals of keeping up screening examinations or discussing concerns about smoking, weight loss, or sexual behavior.
- A specialist may need a more comprehensive history to evaluate a problem with numerous possible causes.

Determining the Scope of Your Patient Assessment: Comprehensive or Focused?

At the outset of each clinical encounter, you will face the common questions, "How much should I do?" and "Should my assessment be comprehensive or focused?" For patients you are seeing for the first time in the office or hospital, you will usually choose to conduct a *comprehensive assessment*,

which includes all the elements of the health history and the complete physical examination. In many situations, a more flexible *focused* or *problem-oriented assessment* is appropriate, particularly for patients you know well returning for routine care, or those with specific “urgent care” concerns like sore throat or knee pain. You will adjust the scope of your history and physical examination to the situation at hand, keeping several factors in mind: the magnitude and severity of the patient’s problems; the need for thoroughness; the clinical setting—inpatient or outpatient, primary or subspecialty care; and the time available. Skill in all the components of a comprehensive assessment allows you to select the elements that are most pertinent to the patient’s concerns yet meet clinical standards for best practice and diagnostic accuracy.

As outlined in [Box 3-1](#), the *comprehensive patient assessment* does more than assess body systems. It is a source of fundamental and personalized knowledge about the patient that strengthens the clinician–patient relationship. Most people seeking care have specific worries or symptoms. The comprehensive examination provides a more complete basis for assessing these concerns and answering patient questions. For the *focused patient assessment*, you will select the methods relevant to thorough assessment of the targeted problem. The patient’s symptoms, age, and health history help determine the scope of the focused examination, as does your knowledge of disease patterns.

See [Chapter 5, Clinical Reasoning, Assessment, and Plan](#), for discussion of the process that underlies and guides clinical decisions, pp. 137–144.

Box 3-1. Patient Assessment: Comprehensive or Focused?	
Comprehensive Assessment	Patient Focused Patient Assessment
<ul style="list-style-type: none">■ Is appropriate for new patients in the office or hospital■ Provides fundamental and personalized knowledge about the patient■ Strengthens the clinician–patient relationship	<ul style="list-style-type: none">■ Is appropriate for established patients, especially during routine or urgent care visits■ Addresses focused concerns or symptoms■ Assesses symptoms restricted to a specific body system■ Applies examination methods relevant to assessing the concern or problem as thoroughly and carefully

- Helps identify or rule out _____ as possible physical causes related to patient concerns
- Provides a baseline for future assessments
- Creates a platform for health promotion through education and counseling
- Develops proficiency in the essential skills of physical examination

Subjective versus Objective Data

As you acquire the techniques of history taking and physical examination, remember the important differences between *subjective information* and *objective information*. Subjective information includes *symptoms* which are health concerns that the patient tells you. Examples include complaints of a sore throat, headache, or pain. It also includes feelings, perceptions, and concerns obtained from the clinical interview. One type of objective information is the physical examination findings or *signs* you detect during the examination. All laboratory and diagnostic testing results are also considered objective information. For example, “chest pain” is subjective information while “tenderness on palpation of anterior chest” is an objective one. Knowing these differences helps you group together the different types of patient information. These distinctions are equally important for organizing written and oral presentations about patients into a logical and understandable format. The clinical record from the Chief Complaint (CC) through the Review of Systems is considered subjective information, whereas all physical examination, laboratory information and test data are objective information.

See the format of the health history on pp. 80–102.

COMPREHENSIVE ADULT HEALTH HISTORY

This section will highlight the key components related to your patient’s health history (Box 3-2). For certain components such as the History of Present Illness (HPI) and Past Medical History (PMH), we provide clarifying

examples of how you would synthesize and properly document this information in the clinical record.

Box 3-2. Components of the Comprehensive Adult Health History

- Initial information
- Chief complaint(s)
- History of present illness
- Past medical history
- Family history
- Personal and social history
- Review of systems

As you learned in [Chapter 1](#), Approach to the Clinical Encounter, when you talk with patients, the health history rarely emerges in this order. The interview is more fluid; you will closely follow the patient's cues to elicit the patient's narrative of illness, provide empathy, and strengthen rapport. You will quickly learn where to fit different aspects of the patient's story into the more formal format of the oral presentation and written record. You will transform the patient's language and story into the components of the health history familiar to all members of the healthcare team. This restructuring organizes your clinical reasoning and provides a foundation for your expanding clinical expertise.

See [Chapter 25](#), Children: Infancy through Adolescence, for the comprehensive history and examination of infants, children, and adolescents, pp. 937–1059.

As you begin your clinical journey, review the components of the adult health history (see [Box 3-2](#)), then study the more detailed explanations that follow ([Box 3-3](#)).

Box 3-3. Details of the Components of the Adult Health History

Identifying
Patient
Information

- **Identifying data**—such as patient's initials, age and gender

Source/Reliability	<ul style="list-style-type: none"> ■ <i>Source of the history</i>—usually the patient, but can be a family member, caregiver or friend, or the clinical record ■ <i>Reliability</i> varies according to the patient’s memory, trust, and mood
Chief Complaint(s)	<ul style="list-style-type: none"> ■ The primary symptom or concern causing the patient to seek care. It may be one or two concerns and rarely more than that
History of Present Illness	<ul style="list-style-type: none"> ■ Amplifies the <i>Chief Complaint</i>; describes the chronology of events as to how each symptom developed ■ Includes patient’s thoughts and feelings about the illness ■ Pulls in relevant portions of the <i>Review of Systems</i>, called “pertinent positives and negatives” (see p. 86)
Past Medical History	<ul style="list-style-type: none"> ■ Lists <i>adult illnesses</i> with dates for events in at least four categories: medical, surgical, obstetric/gynecologic, and psychiatric ■ May list <i>childhood illnesses</i> ■ Includes <i>health maintenance practices</i> such as immunizations, screening tests, lifestyle issues, and home safety
	<ul style="list-style-type: none"> ■ May include <i>medications</i> and <i>allergies</i>
Family History	<ul style="list-style-type: none"> ■ Outlines or diagrams age and health, or age and cause of death, of siblings, parents, and grandparents ■ Documents presence or absence of specific illnesses in family, such as hypertension, diabetes, or type of cancer
Personal and Social History	<ul style="list-style-type: none"> ■ Includes any history of <i>tobacco, alcohol, or recreational drug use</i> ■ Describes <i>sexual history</i> ■ Describes <i>educational level, family of origin, current household, personal interests, and lifestyle</i>
Review of Systems	<ul style="list-style-type: none"> ■ Documents presence or absence of common symptoms related to each of the major body systems

Initial Information

Date and Time of History. The date is always important. Be sure to take note of the time you evaluate the patient, especially in urgent, emergent, or hospital settings.

Identifying Data.

These include age and gender. The patient’s name is frequently abbreviated as initials.

See discussion of gender identity on pp. 91–93.

Source of Information and Reliability.

The *source of information* can be the patient, a family member or friend, a consultant, or the clinical record. Document the patient's *reliability*, if relevant. This judgment reflects the quality of the information provided by the source and is usually made at the end of the interview. For example, "*The patient is vague when describing symptoms, and the details are confusing*" or, "*The patient's spouse is a reliable historian.*"

Chief Complaint

Gathering Information.

The *CC* or *presenting complaint* is the term used to describe the primary problem or condition of the patient prompting the clinician visit (reason for visit). Some prefer the more neutral term "*chief concern.*"

The CC is the starting point that triggers the beginning of information gathering by the clinician. Hopefully by this time, you have established initial rapport that helps a patient willingly elaborate on the CC and their story. Ask "What problem brings you in today?" There is usually one primary complaint with other accompanying minor symptoms. For example, a patient may complain of chest pain with accompanying palpitations and shortness of breath.

Documentation.

When documenting the CC, make every attempt to quote the patient's own words especially if it is descriptive, unusual, or unique. For example, you may document, "My stomach hurts and I feel awful." or "My urine is darkly colored and smells funny." or "I feel like an elephant is sitting on my chest." For those with multiple complaints, one of them may predominate. In the previous example, the "chest pain" can be documented as the CC and will be elaborated fully in the History of Present Illness (HPI) section. The "palpitations" and "shortness of breath" may be included in the HPI but as accompanying symptoms. If there are multiple presenting problems of equal importance, then the CC documentation will list the multiple problems and then each one will be fully described and elaborated in the HPI. If patients have no specific complaints, report their reason for the visit, such as "I have come for my regular checkup."

History of Present Illness

Gathering Information.

The *HPI* is a concise, clear, and chronologic description of the problems prompting the patient's visit, including the onset of the problem, the setting in which it developed, its manifestations, and any treatments to date. **The HPI in its most basic form is the story of the patient's problem.** It should reveal the patient's responses to his or her symptoms and what effect the illness has had on the patient's life. **Always remember, the information flows spontaneously from the patient, but the task of oral and written organization is yours.**

The HPI is where you characterize the CC fully by describing its attributes (Box 3-4). This set of attributes works particularly well for pain-based symptoms, but may also be used, with some modification, to describe CCs such as shortness of breath, cough, or diarrhea.

Box 3-4. Attributes of a Symptom

Attribute	Description	Examples
Location	Where in/on the body the problem, symptom, or pain occur or move to other areas	<ul style="list-style-type: none">■ "Where did the pain start?"■ "Does your pain move anywhere?"
Quality	An adjective describing the type of problem, symptom, or pain	<ul style="list-style-type: none">■ "Can you describe the pain for me?"■ "Tell me how you feel when you . . . (use the patient's words about the quality of the pain)"
Quantity or severity	Patient's nonverbal actions or verbal description as to the degree or extent of the problem, symptom, or pain: pain scale 0–10, comparison of the current problem, symptom, or pain to previous experiences	<ul style="list-style-type: none">■ "On a scale of 1–10, with 10 being the worst possible pain, how would you rate your pain? At its worst? At its best?"■ "How would you characterize the severity of your shortness of breath—mild, moderate, or severe?"■ "Overall, has the pain been getting better,

		worse, or staying the same?"
Timing including:	Describes when the symptom or pain started	
■ Onset	Setting in which it occurs, what actions or circumstances cause the problem, symptom, or pain to occur, worsen, or improve	<ul style="list-style-type: none"> ■ "When did this start?" ■ "Tell me what you were doing when this started?" ■ "Was anything unusual going on in your life when this started?"
■ Duration	How long the problem, symptom, or pain have been present or how long the problem, symptom, or pain last	<ul style="list-style-type: none"> ■ "How long does the headache last?"
■ Frequency	How often the problem, symptom, or pain occur	<ul style="list-style-type: none"> ■ "How often did you vomit yesterday?" ■ "Is the dizziness more frequent today?"
Modifying factors	Actions or activities taken to improve the problem, symptom, or pain and their outcome	<ul style="list-style-type: none"> ■ "Does anything make it worse?" ■ "Does anything make it better?"
Associated manifestations	Other signs or symptoms that occur when the problem, symptom, or pain occur	<ul style="list-style-type: none"> ■ "Do you get nauseous when you are dizzy?" ■ "Are there any other things that happen when you are experiencing this problem?"

There are also helpful mnemonics to assist you in remembering these attributes ([Box 3-5](#)).

Box 3-5. Helpful Mnemonics for Characterizing the Chief Complaint

OPQRST

- **O**nset
- **P**recipitating and **P**alliating factors
- **Q**uality
- **R**egion or **R**adiation
- **S**everity
- **T**iming or **T**emporal characteristics

OLD CARTS

- **O**nset
- **L**ocation
- **D**uration
- **C**haracter
- **A**ggravating or **A**lleviating factors
- **R**adiation

- Timing
- Setting

It is also important to ask about the presence or absence of additional symptoms or other relevant information—such as risk factors for coronary artery disease in patients with chest pain, or current medications in patients with syncope—that may help you generate a list of possible causes (*differential diagnosis*) to explain the patient’s problem or condition. This list will include the *most likely* and, at times, the *most serious* causes, even if less likely. When clinicians obtain a history, they are continually generating possible explanations in their minds, allowing the patient’s answers to direct the logical use of additional probing questions. [This process of probing with questions is similar to testing a hypothesis. With each question, the list of probable diagnoses \(or hypotheses\) is pared down until a few likely choices are left from a formerly longer list of diagnostic possibilities.](#)

You may find this stage of gathering “clinician” information to be challenging because it requires experience and exposure as well as clinical knowledge. In due time, you will learn the appropriate lines of questioning pertinent for a particular CC and their more commonly occurring causes.

[See Chapter 5, Clinical Reasoning, Assessment, and Plan, for the process of clinical reasoning, pp. 136–144.](#)

Documentation.

Structuring how to document the HPI in the clinical record is one of the most daunting tasks for any beginning student. You should learn how to document the patient’s story from the information you have gathered and chronologically organize the events leading up to your clinical interview in a concise and clear manner. [Box 3-6](#) suggests a framework that could guide you in structuring this section of the documentation.

Box 3-6. Suggested Steps in Documenting the HPI

- Start with an opening statement
- Further characterize the chief complaint with attention to chronology of events
- Then describe accompanying symptoms and their pertinence, called pertinent positives
- Include absent symptoms and their pertinence, called pertinent negatives
- Add information from other parts of the health history that are relevant

Opening Statement. Opening statements for the health history documentation provide a foundation for the reader to begin to think of possible causes for the patient's condition (Box 3-7). This first statement should be the CC stated within the patient's clinical context (e.g., critical historical elements most related to the CC that hints to possible causes of the patient's condition).

For example: "JM is a 48-year-old male with poorly controlled diabetes mellitus presenting with 3 days of fever." This example alerts the clinician that the fever may have some connection to the patient's diabetes. It reminds the clinician to think of common possible causes of fever, most likely due to an infection, that typically happen in a patient with diabetes.

Another example is, *"RP is a 23-year-old male with recent travel to Mexico presenting with 1 month of low-grade fever and night sweats."* This statement again hints at possible causes of fever and night sweats in a patient who recently traveled to Mexico. The reader of this documentation may start thinking of infectious etiologies endemic to that region pertinent to this patient's symptoms just by reading the Opening Statement.

Box 3-7. HPI Documentation Example Part 1: Opening Statement

MN is a 54-year-old female with a remote history of intermittent headaches who states that her "head has been aching for the past 3 months."

Elaboration of Chief Complaint with Attention to Chronology. In the HPI, the CC should be documented and well characterized by its attending attributes as described earlier. Based on the patient's responses to your questions, document the information, paying particular attention to the clarity of the story. This section should be a chronologic account of events as well, so pay attention to the timing of symptoms (Box 3-8).

1. **Location**—Examples: area of body, bilateral, unilateral, left, right, anterior, posterior, upper, lower, diffuse or localized, fixed or migratory, radiating to other areas

- 2. Quality**—Examples: dull, sharp, throbbing, constant, intermittent, itching, stabbing, acute, chronic, improving or worsening, red or swollen, cramping, shooting, scratchy
- 3. Quantity or severity**—Examples: 8/10 on the pain scale, moderately dizzy, approximately half a cup of bloody urine
- 4. Timing including:**
 - a. Onset**—Examples: this morning, last night, 6 days ago
 - b. Duration**—Examples: since last night, for the past week, until today, it lasted for 2 hours
 - c. Frequency**—Examples: every 6 hours, daily, comes and goes
- 5. Setting in which it occurs**—Examples: worse when standing, improved with sitting, aggravated by eating, fell going down the stairs, during a football game
- 6. Modifying factors**—Examples: relieved with acetaminophen, no relief with ibuprofen, it felt better/worse when I
- 7. Associated manifestations**—Examples: generalized symptoms (constitutional), frequency and urgency with urination, headache with blurred vision, back pain leads to numbness and tingling down the leg.

One method to maintain clarity of the patient's story is to anchor each event to a timeline or its chronology. For example: *“Two days prior to hospitalization, the patient developed multiple episodes of watery nonbloody diarrhea followed a day later by two episodes of nonbloody vomiting. Six hours prior to hospitalization, the patient developed severe epigastric pain. . . .”* Try to avoid common mistakes such as inconsistent time anchors: *“On June 12, the patient started to develop . . . then 3 days prior to admission . . . then on Monday. . . .”* Try to keep the time anchors consistent to make it easier to follow each event's timeline.

Box 3-8. HPI Documentation Example Part 2: Elaboration of Chief Complaint

MN is a 54-year-old female with a remote history of intermittent headaches who states that her “head has been aching for the past 3 months.”

She was in her usual good health until 3 months prior to consultation when she started experiencing episodes of headache. These episodes occur on both sides of the front of her head without any radiation. They are throbbing and mild to moderately severe in intensity (rated as 3 to 6 out of 10 in the 10-point pain scale). The headaches usually last 4–6 hours, started as one to two episodes a month but now average once a week. The episodes are usually related to stress. The headaches are relieved by sleep and placing a damp cool towel over her forehead. There is little relief from acetaminophen.

Pertinent Accompanying Symptoms and Absent Symptoms. In this section, you should describe any symptoms brought up during the encounter that you believe may be related to the CC, termed *pertinent positives* (Box 3-9). Pertinent positives are “symptoms or signs that you would expect to find if a possible cause for a patient’s problem were true, which then supports this diagnosis.”⁷ For example, in a patient presenting with shortness of breath: “. . . The patient also had an episode of palpitations described as her ‘heart racing really fast’ for approximately less than a minute followed by intense facial flushing.”

You also note the absence of any symptoms related to your differential diagnosis, termed *pertinent negatives*. Pertinent negatives are “expected symptoms or signs that are not present, facts that you would expect to find if a possible cause for a patient’s problem were true, which then weaken this diagnosis by their absence.”⁷ In this same example regarding a patient with shortness of breath: “. . . There was no fever, cough with sputum production, chest pain, nausea or vomiting. He has no prior history of coronary artery disease or anxiety.” Historical information that may be possible causes of shortness of breath to consider in this example is lung infections (fever, cough with sputum production), heart attack (history of coronary artery disease, chest pain), and anxiety. The pertinent positives and especially the negatives clarify the possible causes of the patient’s condition as well as eliminate other less likely possibilities based on the patient’s story.

Box 3-9. HPI Documentation Example Part 3: Pertinent Positive and Negative Symptoms

MN is a 54-year-old female with a remote history of intermittent headaches who states that her “head has been aching for the past 3 months.” She was in her usual good health until 3 months prior to consultation when she started experiencing episodes of headache. These episodes occur on both sides of the front of her head without any radiation. They are described as throbbing, and mild to moderately severe in intensity (rated as 3 to 6 out of 10 in the 10-point pain scale). The headaches usually last 4–6 hours, started as one to two episodes a month but now average once a week. The episodes are usually related to stress. The headaches are relieved by sleep and placing a damp cool towel over her forehead. There is little relief from acetaminophen.

MN has missed work on several occasions because of associated nausea and occasional vomiting during the episodes. There are no associated visual changes, motor-sensory deficits, loss of consciousness, or paresthesia.

Additional Pertinent Information. Here you should note any additional facts pertinent to the CC, regardless of where they are typically documented (Box 3-10). For example, if your patient has a fever and cough whom you believe has pneumonia, you may want to include the patient’s smoking history in the HPI. For a patient with fever and weight loss whom you think may have tuberculosis, you may want to include a history of living in a homeless shelter and possible close contact with persons with pulmonary TB. These two facts would typically be documented in the social history, but for these examples they are included in the HPI because they may have an impact on the evolving list of possible causes of the CC. Do not document these items twice. For example, for the patient who smokes in the example above, when you get to smoking in the social history, you can simply write “as per HPI” unless you are providing additional information.

Often, it is helpful to end your HPI by documenting how and why the patient came to seek medical attention. This concluding statement in the HPI gives insight into the severity of the condition, as well as the patient’s motivations for seeking care. For example: “*He went to his primary doctor when the fevers did not resolve with acetaminophen.*” or “*He was brought to the ER by ambulance when he nearly passed out on the subway.*”

See Table 3-1 for other suggested HPI templates as well as representative examples, pp. 109–110.

Box 3-10. HPI Documentation Example Part 4: Additional Pertinent Information

MN is a 54-year-old female with a remote history of intermittent headaches who states that her “head has been aching for the past 3 months.” She was in her usual good health until 3 months prior to consultation when she started experiencing episodes of headache. These episodes occur on both sides of the front of her head without any radiation elsewhere. They are described as throbbing, and mild to moderately severe in intensity (rated as 3 to 6 out of 10 in the 10-point pain scale). The headaches usually last 4–6 hours, started as one to two episodes a month but now average once a week. The episodes are usually related to stress. The headaches are relieved by sleep and placing a damp cool towel over her forehead. There is little relief from acetaminophen. MN has missed work on several occasions because of associated nausea and occasional vomiting during the episodes. There are no associated visual changes, motor-sensory deficits, loss of consciousness, or paresthesia.

She had headaches with nausea and vomiting beginning at age 15 years. These recurred throughout her mid-20s, then decreased to one every 2 or 3 months, and almost disappeared. She thinks her headaches may be like those in the past but wants to be sure because her mother had a headache just before she died of a stroke. She is concerned because her headaches interfere with her work and make her irritable with her family. She reports increased pressure at work from a demanding supervisor as well as being worried about her daughter. She eats three meals a day and drinks three cups of coffee a day and tea at night. Due to the increasing frequency of the headaches, she decided to come to the clinic today.

Past Medical History

Gathering Information.

The PMH includes all medical problems of the patient whether they are currently active or remote. It should include *childhood illnesses, adult illnesses* and its four areas: *medical, surgical, psychiatric, obstetric/gynecologic* health information. Also ask for information regarding the patient’s immunizations, and age-appropriate preventive measures such as colonoscopy and mammography are also included in this section. A statement of the patient’s general state of health may also be included in this section. You may ask: “*Over your lifetime, how would you describe your health status?*”

Childhood Illnesses: Ask patients about illnesses such as measles, rubella, mumps, whooping cough, chickenpox, rheumatic fever, scarlet fever, and polio. Also included are any chronic childhood illnesses such as asthma or diabetes mellitus.

Adult Illnesses: Ask the patient to provide information in each of the four areas:

- *Medical*: Ask about illnesses such as diabetes, high blood pressure, heart attack, hepatitis, asthma, and human immunodeficiency virus (HIV), seizures, arthritis, tuberculosis, and cancer as well as time frame and hospitalizations.
- *Surgical*: Ask dates and types of operations or procedures. If they are unable to recall the name of the operation or procedure, ask for the reason why it was performed (indication).
- *Obstetric/Gynecologic*: Ask about obstetric history, menstrual history, methods of contraception, and sexual function.

See Chapter 26, Pregnant Woman, for discussion of the methods of contraception, pp. 1115–1116.

- *Psychiatric*: Ask patient for any illnesses such as depression, anxiety, suicidal ideations/attempts; including time frame, diagnoses, hospitalizations, and treatments (Box 3-11).

See Chapter 9, Cognition, Behavior, and Mental Status, for discussions of depression, suicidality, and psychotic disorders, pp. 247–257.

Box 3-11. Mental Health

Cultural constructs of mental and physical illness vary widely, leading to differences in social acceptance and attitudes. Think how easy it is for patients to talk about diabetes and take insulin compared with discussing schizophrenia and using psychotropic medications. Ask open-ended questions initially. *“Have you ever had any problem with emotional or mental illnesses?”*

Then move to more specific questions such as *“Have you ever seen a counselor or psychotherapist?”* *“Have you ever taken medication for a mental health condition?”* *“Have you ever been hospitalized for an emotional or mental health problem?”* *“What about members of your family?”*

For patients with depression or thought disorders such as schizophrenia, take a careful history of their symptoms and course of illness. Watch for mood changes or symptoms such as fatigue, unusual tearfulness, appetite or weight changes, insomnia, and vague somatic complaints.

Two validated screening questions for depression are: *“Over the past 2 weeks, have you felt down, depressed, or hopeless?”* and *“Over the past 2 weeks, have you felt little interest or pleasure in doing things?”*⁸

If the patient seems depressed, always ask about suicide: *“Have you ever thought about hurting yourself or ending your life?”* As with chest pain, you must evaluate severity—both depression and angina are potentially lethal.

Many patients with psychotic disorders like schizophrenia are living in the community and can tell you about their diagnoses, symptoms, hospitalizations, and current medications. Investigate whether their symptoms and level of function are stable and review their support systems and plan of care.

- *Health Maintenance*: Ask about immunizations and screening tests. For *immunizations*, find out whether the patient has received vaccines for tetanus, pertussis, diphtheria, polio, measles, rubella, mumps, influenza, varicella, hepatitis B virus (HBV), human papillomavirus (HPV), meningococcal disease, *Haemophilus influenzae* type B, pneumococci, and herpes zoster. For *screening tests*, review tuberculin tests, Pap smears, mammograms, stool tests for occult blood, colonoscopy and cholesterol tests, together with results and when they were last performed.

Documentation.

The information gathered from the PMH is typically documented under separate headings: *Past Medical History* (which includes child and adult illnesses), *Past Surgical History*, *Obstetrics and Gynecologic History*, and *Psychiatric History*. For example:

Childhood Illnesses: Measles, chickenpox. No scarlet fever or rheumatic fever.

Adult Illnesses: Medical: Pyelonephritis, 2016, with fever and right flank pain; treated with ampicillin; developed generalized rash with itching several days later; no recurrence of infection. Last dental visit 2 years ago. *Surgical*: Tonsillectomy, age 6; appendectomy, age 13. Sutures for laceration, 2012, after stepping on piece of glass. *Ob/Gyn*: G3P3 (3-0-0-3), with normal vaginal deliveries. Three living children. Menarche age 12. Last menses 6 months ago. *Psychiatric*: None.

Gravida (G)—Number of pregnancies; Parity (P)—Number of deliveries (term, preterm, abortions [spontaneous abortions and terminated pregnancies], and living children); see Chapter 26, Pregnant Woman, p. 1091.

Health Maintenance: Immunizations: Oral polio vaccine, year uncertain; tetanus shots × 2, 1982, followed with booster 1 year later; flu vaccine,

2000, no reaction. *Screening tests:* Last Pap smear, 2018, normal. Mammograms, 2019, normal.

Information regarding the patient's immunizations and age-appropriate preventive measures, such as screening tests, are included in this section under the heading *Health Maintenance*.

Allergies. Ask about *specific reactions* to each medication. Also ask allergies to foods, insects, or environmental factors. Try to differentiate the terms adverse drug reaction, allergic reaction, and side effect of a medication. An *adverse drug reaction* is any “noxious and unintended response to a drug which occurs at doses normally used in humans for prophylaxis, diagnosis, or therapy of disease or for the modification of physiologic function.”⁹ An *allergy* is an adverse drug reaction mediated by an immune response (e.g., generalized rash, wheezing, or appearance of hives). A *side effect* is an expected and known effect of a drug that is not the intended therapeutic outcome (e.g., nausea, constipation). Often, your patient may report an “allergy” to a medication when it was instead a side effect. For example, a patient may relate a penicillin allergy that was actually nausea after taking a penicillin-based antibiotic in the past. This may have untoward consequences on future decisions about administering antibiotics by limiting possible alternatives.

Medications. Medications should be carefully documented, including name, dose, route, and frequency of use. Also list nonprescription or over-the-counter (OTC) medications, vitamins, mineral or herbal supplements, eye drops, ointments, oral contraceptives, home remedies, and medicines borrowed from family members or friends. Ask patients to bring in all medications, so that you can see exactly what they take (Fig. 3-2).



FIGURE 3-2. Reviewing and reconciling patient's medications. (Used with permission from Shutterstock. By Burlingham.)

Family History

The *Family History* is a record of health information about the patient and his or her immediate relatives. It lists the age and health, or age and cause of death, of each immediate relative including parents, grandparents, siblings, children, and grandchildren. Review each of the following conditions and record whether they are present or absent in the family: hypertension, coronary artery disease, elevated cholesterol levels, stroke, diabetes, thyroid or renal disease, arthritis, tuberculosis, asthma or lung disease, headache, seizure disorder, mental illness, suicide, substance abuse, and allergies, as well as symptoms reported by the patient. Ask about any history of breast, ovarian, colon, or prostate cancer. Although diagrammatic representation or a medical family tree clearly illustrates genetically inherited conditions, this may not be possible in the advent of the use of the EHR for clinical documentation.

Personal and Social History

The *Social History* includes the patient's *Personal History* which captures their personality and interests, their coping style, strengths, and concerns. It attempts to personalize your relationship with the patient and builds rapport. This personal history includes their *sexual orientation and gender identification (SOGI)*, place of birth, and personal environmental map; *occupation and education*; significant *relationships* including *safety* in those relationships; *home environment* including family and household

composition; important *life experiences* such as military service, job history, financial situation, and retirement; *leisure activities*; *sexuality, spirituality*; and *social support systems*. Baseline *level of function*, that is, activities of daily living (ADLs) is particularly important in older adults or patients with disabilities (Box 3-12).

See Chapter 27 for discussion of ADLs in older adults, pp. 1137–1139.

Box 3-12. Basic and Instrumental Activities of Daily Living

Basic ADLs

- Ambulating
- Feeding
- Dressing
- Toileting
- Bathing
- Transferring

Instrumental ADLs

- Using the telephone
- Shopping
- Preparing food
- Housekeeping
- Doing laundry
- Using transportation
- Taking medicine
- Managing money

Other parts of the *Social History* include *tobacco, illicit drug, and alcohol use*. It also includes *lifestyle habits that promote health or create risk*: exercise and nutrition including frequency of exercise, usual daily food intake, dietary supplements or restrictions, and use of coffee, tea, and other caffeinated beverages; safety measures including use of seat belts, bicycle helmets, sunblock, smoke detectors, firearm and other devices related to specific hazards.

Sexual Orientation and Gender Identity.

Discussing sexual orientation and gender identity (SOGI) touches a vital and multifaceted core of your patients' lives (Box 3-13). Reflect on any biases you may have so that they do not interfere with professional responses to your patients' disclosures and concerns. A supportive nonjudgmental approach is essential for exploring your patients' health and well-being.¹⁰ Asking patients their SOGI will enable you to provide relevant, specific, and compassionate care that is patient centered and grounded in appropriate language.

Box 3-13. Terminology and Definitions

Assigned sex	Biologic sex designated at birth, usually based only on the appearance of genitalia
Sexual orientation	Person's physical, romantic, and/or emotional attraction to another person
Gender identity	Individual's internal sense of being male, female, or something else; this is not necessarily visible to others
Gender expression	External manifestations of gender, expressed through a person's name, pronouns, clothing, haircut, behavior, voice, and/or body characteristics
Transgender (trans)	Person whose gender identity, expression, or behavior is different from those typically associated with assigned sex at birth
Transgender man (transman)	Individual who currently identifies as a man but was assigned female at birth
Transgender woman (transwoman)	Individual who currently identifies as a woman but was assigned male at birth
Cisgender	Person whose gender identity, expression, or behavior is the same as those typically associated with assigned sex at birth
Gender nonbinary/genderqueer	Individual who identifies as neither entirely male nor entirely female
Transition	Period when a person begins living as the gender with which they identify rather than the gender they were assigned at birth, which often includes changing their first name and dressing and grooming differently; transitioning may or may not also include medical and legal aspects, including taking hormones, having surgery, or changing identity documents

Adapted with permission from the National Center for Transgender Equality. Available at: <https://transequality.org/issues/resources/tips-journalists>. Accessed April 23, 2019.

Some questions may need to be asked at every visit, as SOGI can be fluid, especially in adolescents, and clinicians should recall that many patients may have sexual encounters that may not be predicted by their declared orientation.¹¹ Clinicians should not assume the sexual orientation or gender identity of patients is the same as prior visits or is based on behavior, appearance, or genders of partners. For example, many males do not identify as gay but have same-sex partners, and one study found that 81% of females with same-sex attraction also report having sexual experiences with males.¹²

Instead, you should ask open-ended questions and use language that is inclusive, allowing your patient to decide when and what to disclose:

Sample questions:

- *“How would you describe your sexual orientation?”* The range of responses can include heterosexual or straight, lesbian, gay, bisexual, pansexual, queer, and questioning, among others.
- Continue with *“How would you describe your gender identity?”* Responses include male, female, transgender, transmale, transfemale, genderqueer, gender nonbinary, unsure or questioning, or even “prefer not to answer.”
- *“What is the sex on your original birth certificate?”* This question helps elicit further gender history when asked as a follow-up to gender identity and will give the clinician a sense of which organs the patient may have in order to help guide STI and cancer screening recommendations.

Familial and Social Relationships.

Social relationships have short- and long-term effects on mental health, health behavior, and physical health.¹³ Many studies provide evidence that social ties influence health behaviors that promote health and prevent illness (e.g., exercise, consuming nutritionally balanced diets, adherence to medical regimens) and those that undermine health (e.g., smoking, excessive weight gain, drug abuse, heavy alcohol consumption).^{13,14} Ask about parents, children, partners, friends, acquaintances, and distant relatives. Seek those that your patient identifies as providing *social support*, which refers to the emotionally sustaining qualities of relationships, or to those who provide a sense that the patient is loved, cared for, and listened to.^{15,16}

Detecting Threatening Relationships. While social relationships are the central source of emotional support for most patients, they can also be stressful, overburdened, strained, conflicted, or abusive, which then undermine the patient’s health (Box 3-14).¹³ Experts recommend beginning with normalizing statements such as *“Because abuse is common in many of my patients’ lives, I’ve begun to ask about it routinely.”* Disclosure is more likely when probing questions lead and then in-depth direct questions follow. *“Are you in a relationship where you have been hit or threatened?”* with a

pause to encourage the patient to respond. If the patient says no, continue with *“Has anyone ever treated you badly or made you do things you don’t want to do?”* or *“Is there anyone you are afraid of?”* or *“Have you ever been hit, kicked, punched, or hurt by someone you know?”* Following disclosure, empathic validating and nonjudgmental responses are critical, but currently occur less than half the time.

Box 3-14. Clues to Physical and Sexual Abuse

Be alert to the unspoken clues to abuse, often present in the growing numbers of victims of human sex trafficking in the United States and internationally, estimated at 50,000 women and children annually in the United States alone.^{17,18}

- Injuries that are unexplained, seem inconsistent with the patient’s story, are concealed by the patient, or cause embarrassment
- Delay in getting treatment for trauma
- History of repeated injuries or “accidents”
- Presence of alcohol or drug abuse in patient or partner
- Partner tries to dominate the visit, will not leave the room, or seems unusually anxious or solicitous
- Pregnancy at a young age; multiple partners
- Repeated vaginal infections and sexually transmitted infections (STIs)
- Difficulty walking or sitting due to genital/anal pain
- Vaginal lacerations or bruises
- Fear of the pelvic examination or physical contact
- Fear of leaving the examination room

When you suspect abuse, it is important to spend part of the visit alone with the patient. You can use the transition to the physical examination as a reason to ask others to leave the room. If the patient is also resistant, do not force the situation, potentially placing the patient, who may be a survivor, in jeopardy.

See Chapter 6, Health Maintenance and Screening, for discussion of intimate partner violence and domestic abuse, pp. 169–172; Chapter 25, Children: Infancy through Adolescence, Table 25-11, Physical Signs of Sexual Abuse, p. 1073; Chapter 26, Pregnant Woman, for intimate partner violence during pregnancy, pp. 1108–1109.

Alcohol History.

It is important to learn about your patient’s *patterns* of alcohol consumption, not just their average levels of consumption. *“Tell me about your use of*

alcohol” is an opening query that avoids the easy yes-no response. Positive answers to two additional questions are highly suspicious for problem-drinking: “*Have you ever had a drinking problem?*” and “*When was your last drink?*”, especially if the night before.¹⁹

The most widely used screening questions are the **CAGE** questions about Cutting down, Annoyance when criticized, Guilty feelings, and Eye openers.²⁰ Two or more affirmative answers to the CAGE Questionnaire suggest lifetime alcohol abuse and dependence alcohol use disorders (AUDs) and have a sensitivity that ranges from 43% to 94% and specificity ranging from 70% to 96%.^{21,22} A more preferred well-validated short screening test is the Alcohol Use Disorders Identification Test-Concise (AUDIT-C).²³ It identifies not just the harmful drinkers detected by the CAGE, but also hazardous drinkers, who have not yet reached that level of harm and who may respond better to interventions aimed at reducing their consumption.²⁴

If you detect misuse, ask about blackouts (loss of memory about events during drinking), seizures, accidents or injuries while drinking, job problems, and conflict in personal relationships.

See Chapter 6, Health Maintenance and Screening, for further discussion of screening for alcohol misuse, pp. 176–178.

Tobacco Use History.

Determine tobacco use, including the type (smoking, chewing). Examples: “Do you smoke?” “Have you ever smoked?” “What do you smoke?” “How many cigarettes per day? For how many years?” “Do you chew tobacco?” Cigarettes are often reported in pack-years. It is a way to measure the amount a person has smoked over a period of time. It is calculated by multiplying the number of packs of cigarettes smoked per day by the number of years the person has smoked.²⁵ For example, a person who has smoked 1½ packs a day for 12 years has an 18–pack-year history. If someone has quit, note for how long and note as a former smoker.

See Chapter 6, Health Maintenance and Screening, for further discussion of screening for tobacco misuse, pp. 178–180.

Illicit Drug Use History.

The National Institute on Drug Abuse recommends first asking a highly sensitive and specific single question: *“How many times in the past year have you used an illegal drug or used a prescription medication for nonclinical reasons?”*^{26,27} If the response is positive, ask specifically about nonclinical use of illicit and prescription drugs: *“In your lifetime, have you ever used marijuana; cocaine; prescription stimulants; methamphetamines; sedatives or sleeping pills; hallucinogens like lysergic acid diethylamide (LSD), ecstasy, or mushrooms; street opioids like heroin or opium; prescription opioids like fentanyl, oxycodone, or hydrocodone; or other substances?”* For those answering yes, a series of further questions is recommended.²⁶

See Chapter 6, Health Maintenance and Screening, for further discussion of screening for substance use disorders, pp. 170–171.

Sexual History.

Exploring the sexual history can be lifesaving. Sexual behaviors determine risks for pregnancy, STIs, and HIV; good interviewing helps prevent or reduce these risks and promote and maintain health.^{28,29} Sexual practices may be directly related to the patient’s symptoms and integral to both diagnosis and treatment. Many patients express their concerns more freely when you ask about sexual health. In addition, sexual dysfunction may result from medications or clinical issues that can be readily corrected.

Answering questions about sexual health may be uncomfortable for some patients, particularly if they have experienced judgment or discrimination. Acknowledging and validating these feelings and experiences and providing reassurance that all patients are asked these questions, can help build an environment of understanding and respect.

You can elicit the sexual history at multiple points in the interview. If the CC involves genitourinary symptoms, include questions about sexual health as part of expanding and clarifying the patient’s story. For patients with vaginas, you can ask these questions during the Obstetric/Gynecologic section of the PMH. You can include the sexual history in discussions about Health Maintenance, or in the Social History as you explore lifestyle issues and important relationships. In a comprehensive history, you can also ask about

sexual practices during the Review of Systems. Do not forget to cover the sexual history in older patients and patients living with disabilities or chronic illnesses.

An orienting sentence or two are often helpful. “To help me take better care of you, I need to ask you some questions about your sexual health and practices” or “I routinely ask all patients about their sexual function.” For more specific complaints you might state, *“To figure out why you have this discharge and what we should do, I need to ask some questions about your sexual activity.”* If you are straightforward, the patient is more likely to follow your lead.

In order to broach this sensitive topic using appropriate, direct but also sensitive questioning, it is often helpful to use a sexual history script that includes questions about sexual problems or concerns.³⁰ Students have reported that having a written script improves ease of learning sexual history-taking skills.³¹ The most common sexual history script is the 5 Ps (*partners, practices, protection from STIs, past history of STIs, and prevention of pregnancy*) from the Centers for Disease Control and Prevention (CDC) that outlines the important elements of a sexual risk assessment ([Box 3-15](#)).^{32,33} It has been recommended that a sixth “P” for “plus” be added. The “plus” should encompass an assessment of trauma, violence, sexual satisfaction, sexual health concerns/problems, and support for gender identity and sexual orientation.³⁰

These questions are designed to help patients reveal their concerns. [Note that these questions make no assumptions about marital status, sexual orientation, or attitudes about pregnancy or contraception.](#) Listen to each of the patient’s responses, and invite additional history as indicated. To elicit information about sexual behaviors, you will need to ask more specific and focused questions.

Use specific language. Refer to genitalia with explicit words. Choose words that are understandable and explain what you mean. Be aware to avoid referring to body parts with language that might increase a patient’s discomfort with how they now identify, especially for transgender and gender nonbinary patients. For example, transmasculine patients may use the term “*front hole*” or “*bottom*” to describe the vagina and “*chest*” rather than

breasts. You should attempt to refer to body parts with gender-neutral language whenever possible or better yet, ask the patient what terms they use for their own body parts and then use those terms throughout the visit.³⁴ Inquire about the use of toys or other objects for sex. If a patient is engaging in anal sex, a clinician should clarify if they are engaging in insertive (“top”) or receptive (“bottom”) penetration or both.

See SOGI questions in Social History section on p. 91.

Box 3-15. Sexual History: The Five Ps+

General	<ul style="list-style-type: none"> ■ <i>“Do you have any specific concerns or questions we can start with, about your sexual health or sexual practices?”</i>
Partners	<ul style="list-style-type: none"> ■ <i>“When was the last time you had intimate physical contact with someone?” “Did that contact include sexual intercourse?”</i> The term “sexually active” can be ambiguous. Patients have been known to reply, <i>“No, I just lie there.”</i> ■ <i>“What are the genders of your sexual partners?”</i> Asking broad open-ended questions with gender-neutral terms validates the wide diversity of sex and gender and allows the patient to provide a more accurate representation of their history, instead of asking <i>“Do you have sex with men, women, or both?”</i> Patients may have same-sex partners, yet not consider themselves gay, lesbian, or bisexual. Some gay and lesbian patients have had opposite-sex partners. ■ <i>“How many sexual partners have you had in the last 6 months? In the last 5 years? In your lifetime?”</i> These questions make it easy for the patient to acknowledge multiple partners. ■ Ask, <i>“Have you had any new partners in the past 6 months?”</i> If patients question why this information is important, explain that new partners or multiple partners over a lifetime can raise the risk for STIs.
Practices	<ul style="list-style-type: none"> ■ <i>“How do you have sex?”</i> or <i>“What kinds of sex are you having?”</i> (e.g., oral sex, vaginal sex, anal sex, sharing sex toys) ■ <i>“What parts of your body do you use for sex?”</i> or <i>“What body parts go where, when you are sexually active?”</i> (penis, mouth, anus, vagina, hands, toys and other objects)
Protection from STIs	<ul style="list-style-type: none"> ■ <i>“What do you do to protect yourself from HIV and STIs?”</i> ■ Ask about routine use of condoms. <i>“Can you tell me when you use condoms? With which partners?”</i> are open-ended questions that do not presume an answer. If never: <i>“There are a lot of reasons why people don’t use condoms. Can you tell me why you are not using them for sex?”</i> ■ It is important to ask all patients, <i>“Do you have any concerns about HIV infection or AIDS?”</i> since infection can occur in the absence of risk factors.
Past history of	<ul style="list-style-type: none"> ■ <i>“Have you ever had a sexually transmitted infection (e.g., gonorrhea, chlamydia, herpes, genital warts, syphilis)?”</i> If yes: <i>“What kind have you</i>

STIs	<p><i>had?” “When did you have it?” “How were you treated/what medications did you take?”</i></p> <ul style="list-style-type: none"> ▪ <i>“Have you ever been tested for any (other) STIs?” If yes: “When and what were the test results?”</i>
Pregnancy plans	<ul style="list-style-type: none"> ▪ For all patients: <i>“Do you have any plans or desires to have (more) children?”</i> ▪ For opposite sex partners: <i>“Are you concerned about getting pregnant or getting your partner pregnant?” “Are you doing anything to prevent yourself or your partner from getting pregnant?” “Do you want information on birth control?” “Do you have any questions or concerns about pregnancy prevention?”</i>
Plus	<ul style="list-style-type: none"> ▪ The “plus” should encompass an assessment of trauma, violence, sexual satisfaction, sexual health concerns/problems, and support for sexual orientation and gender identity (SOGI).

Sources: U.S. Department of Health and Human Services: Centers for Disease Control and Prevention. *Taking a Sexual History: A Guide to Taking a Sexual History*. CDC Publication 99–8445. Centers for Disease Control and Prevention; 2005. Available at <https://www.cdc.gov/std/treatment/sexualhistory.pdf>. Accessed April 30, 2019; National LGBT Health Education Center. Taking routine histories of sexual health: a system-wide approach for health centers. Available at <https://www.lgbthealtheducation.org/publication/taking-routine-histories-of-sexual-health-a-system-wide-approach-for-health-centers>. Accessed April 30, 2019; and Rubin ES et al. *J Sex Med*. 2018;15:1414–1425.

Spiritual History.

Taking a spiritual history is a process of interviewing patients to better understand their spiritual and/or religious needs and resources.³⁵ Many patients would like their clinicians to ask about their religious and/or spiritual beliefs,^{36–41} yet many do not.⁴² Inquiring about a patient’s spirituality can convey compassion and hope and increase a patient’s sense of being understood by their clinicians.⁴¹

Your role is to conduct a spiritual history as part of your comprehensive health history in the personal and social history portions. A spiritual history may be taken as part of a new patient visit, annual examination, or a follow-up visit. Keep it patient centered and listen actively.⁴³ Several formats for spiritual histories exist including FICA, HOPE, and Open Invite.⁴⁴ The most widely used is the FICA Spiritual Tool, which is an acronym for **F**aith or **B**eliefs, **I**mportance and **I**nfluence, **C**ommunity and **A**ddress (**Box 3-16**).^{35,43,45} Use FICA as a guide for opening up a discussion about spiritual issues. It typically only takes about 2 minutes.⁴⁵

Box 3-16. FICA Spiritual Tool

Faith or Beliefs	<ul style="list-style-type: none">▪ <i>What is your faith or belief?</i>▪ <i>Do you consider yourself spiritual or religious?</i>▪ <i>What things do you believe in that give meaning to your life?</i> If the patient responds “No,” then you might ask, “<i>What gives your life meaning?</i>”▪ Sometimes patients respond with answers such as family, career, or nature. The question of meaning should also be asked even if people answer yes to spirituality.
Importance and Influence	<ul style="list-style-type: none">▪ <i>Is it important in your life?</i>▪ <i>What importance does your spirituality have in your life?</i>▪ <i>Has your spirituality influenced how you take care of yourself, your health?</i>▪ <i>What influence does it have on how you take care of yourself?</i>▪ <i>How have your beliefs influenced your behavior during this illness?</i>▪ <i>Does your spirituality influence you in your healthcare decision making (e.g., advance directives, treatment, etc.)?</i>▪ <i>What role do your beliefs play in regaining your health?</i>
Community	<ul style="list-style-type: none">▪ <i>Are you part of a spiritual or religious community? Is this a support to you and how?</i>▪ <i>Is there a group of people you really love or who are important to you?</i>
Address	<ul style="list-style-type: none">▪ <i>How would you like me, your healthcare provider, to address these issues in your health care?</i>

Source: Borneman T et al. *J Pain Symptom Manage*. 2010;40(2):163–173; Puchalski C, Romer AL. *J Palliat Med*. 2000;3(1):129–137. Reprinted with permission from Christina Puchalski, MD.

If spiritual struggle is identified, then a referral should be made to a hospital chaplain. Chaplains are members of the interdisciplinary team who are specially trained to provide spiritual care to patients of any religion, spirituality, or none at all. Chaplains conduct comprehensive spiritual assessments of patients’ spiritual needs, hopes, and resources; develop care plans aligned with the physician’s overall plan; and intervene to address patients’ spiritual needs.

Summary of Social History.

Box 3-17 summarizes several questions you can ask your patient regarding the various sections of the Social History. In time, you will learn to intersperse these questions throughout the interview to make the patient feel more at ease and enhance rapport.

Box 3-17. Social History: Sample Questions

Social Domain	History Sample Questions
Sexual orientation and gender identity	<ul style="list-style-type: none"> ■ How would you describe your sexual orientation? ■ How would you describe your gender identity? ■ What is the sex on your original birth certificate?
Personal geographic map	<ul style="list-style-type: none"> ■ Where were you born? ■ How long have you lived in the United States? In New York? ■ Where do you currently live?
Significant relationships	<ul style="list-style-type: none"> ■ Do you have a life partner, spouse, significant other? ■ Do you have any children? ■ Are there times in your relationship that you felt afraid or unsafe?
Local support systems	<ul style="list-style-type: none"> ■ Who lives with you at home? ■ Are there friends or family nearby? ■ With whom do you spend your day?
Work History/Occupation	<ul style="list-style-type: none"> ■ Are you currently working? ■ What kind of jobs have you had in the past? ■ Have you ever held more than one job at a time? ■ What did you do before you retired? Is that what you have always done? ■ Tell me what that job is like for you. What are your hours like? ■ Do you feel secure in your job? ■ Do you think anything at work is making you feel sick or affecting your symptoms?
Education	<ul style="list-style-type: none"> ■ What is the highest level of school that you have completed? ■ Where did you go to school?
Lifestyle	<ul style="list-style-type: none"> ■ What do you do when you are not working or going to school? ■ Can you walk me through a typical day? ■ Do you travel?
Activities of daily living	<ul style="list-style-type: none"> ■ How do you get around the house? ■ Do you need help with dressing or bathing? ■ How do you travel outside of your home?
Nutrition	<ul style="list-style-type: none"> ■ Tell me about your eating habits. ■ Do you eat fresh fruits and vegetables? ■ Do you maintain the same weight? ■ Are you happy with your weight? ■ What do you eat on a typical day? ■ Do you cook at home? Do you eat out?
Exercise	<ul style="list-style-type: none"> ■ Do you get a chance to exercise? ■ Do you exercise regularly?

	<ul style="list-style-type: none"> ■ How often do you exercise? ■ What form of exercise do you enjoy?
Alcohol use	<ul style="list-style-type: none"> ■ Tell me about your use of alcohol. ■ Have you ever had a drinking problem? ■ When was your last drink?
Tobacco use	<ul style="list-style-type: none"> ■ Do you smoke? ■ Have you ever smoked? ■ What do you smoke? ■ How many cigarettes per day? For how many years? Do you chew tobacco?
Illicit drug use	<ul style="list-style-type: none"> ■ How many times in the past year have you used an illegal drug or used a prescription medication for nonclinical reasons?
Safety measures	<ul style="list-style-type: none"> ■ Have you ever been seriously injured? (How)? How about anyone that you know? ■ Do you always wear a seat belt? ■ Do you own a firearm? Does someone you live with own a firearm? How do you keep it safely stored? ■ Where do you keep your medications? Cleaning materials? ■ How do you protect yourself from the sun?
Spirituality	<ul style="list-style-type: none"> ■ What is your faith or belief? ■ Do you consider yourself spiritual or religious? ■ What things do you believe that give your life meaning and purpose? ■ Are you active in your faith community? ■ Are you a part of a religious or spiritual community? Do you have access to what you need/want to apply your faith/beliefs? ■ Do any of your beliefs conflict with your medical treatments?
Sexual history	<ul style="list-style-type: none"> ■ Do you have any specific concerns or questions we can start with, about your sexual health or sexual practices? ■ When was the last time you had intimate physical contact with someone? ■ How do you have sex? ■ What are the genders of your sexual partners?

Review of Systems

The *Review of Systems* questions may uncover problems or symptoms that you or the patient may have overlooked, particularly in areas unrelated to the HPI. This is an inquiry method called *scanning*⁷ in which you ask patients questions regarding dysfunctions in different organ systems. These “yes-no” questions should come at the end of the interview. This section of the health history is useful when your clinical reasoning process has run aground. By

going over the Review of Systems, you may uncover supporting facts that may generate new possibilities for your patient's problems.

It is helpful to prepare the patient by saying, *"The next part of the history may feel like a lot of questions, but it is important to make sure we have not missed anything. I would just like you to answer yes or no to each question."* Think about asking a series of questions going from "head to toe." Start with a fairly general question as you address each of the different systems, then shift to more specific questions about systems that may be of concern. Examples of starting questions are, *"How are your ears and hearing?" "How about your lungs and breathing?" "Any trouble with your heart?" "How is your digestion?" "How about your bowels?"*

Understanding and using Review of Systems questions (Box 3-18) may seem challenging at first. Keep your technique flexible. The need for additional questions will vary depending on the patient's age, complaints, and general state of health and your clinical judgment. Remember that major symptoms discovered during the Review of Systems which may be related to the patient's CC (pertinent positives) should be moved to the History Present Illness in your write-up.

Recall the discussion of the role of pertinent positives and negatives in establishing the differential diagnosis, p. 86.

Box 3-18. Review of Systems

For each regional system, ask: *"Have you ever had any . . .?"*

- **General:** Usual weight, recent weight change; weakness, fatigue, or fever.
- **Skin:** Rashes, lumps, sores, itching, dryness, changes in color; changes in hair or nails; changes in size or color of moles.
- **Head, Eyes, Ears, Nose, Throat (HEENT):**
 - *Head:* Headache, head injury, dizziness, lightheadedness. *Eyes:* Vision, glasses or contact lenses, pain, redness, excessive tearing, double or blurred vision, spots, specks, flashing lights, glaucoma, cataracts. *Ears:* Hearing, tinnitus, vertigo, earaches, infection, discharge. If hearing is decreased, use or nonuse of hearing aids. *Nose and sinuses:* Frequent colds, nasal stuffiness, discharge, or itching, hay fever, nosebleeds, sinus trouble. *Throat (or mouth and pharynx):* Condition of teeth and gums, bleeding gums, dentures, if any, and how they fit, sore tongue, dry mouth, frequent sore throats, hoarseness.
- **Neck:** "Swollen glands," goiter, lumps, pain, or stiffness in the neck.
- **Breasts:** Lumps, pain, or discomfort, nipple discharge.

- **Respiratory:** Cough, sputum (color, quantity; presence of blood or *hemoptysis*), shortness of breath (*dyspnea*), wheezing, pain with a deep breath (*pleuritic pain*).
- **Cardiovascular:** “Heart trouble”; high blood pressure; rheumatic fever; heart murmurs; chest pain or discomfort; palpitations; shortness of breath; need to use pillows at night to ease breathing (*orthopnea*); need to sit up at night to ease breathing (*paroxysmal nocturnal dyspnea*); swelling in the hands, ankles, or feet (*edema*).
- **Gastrointestinal:** Trouble swallowing, heartburn, appetite, nausea. Bowel movements, stool color and size, change in bowel habits, pain with defecation, rectal bleeding or black or tarry stools, hemorrhoids, constipation, diarrhea. Abdominal pain, food intolerance, excessive belching or passing of gas. Jaundice, liver, or gallbladder trouble.
- **Peripheral Vascular:** Intermittent leg pain with exertion (*claudication*); leg cramps; varicose veins; past clots in the veins; swelling in calves, legs, or feet; color change in fingertips or toes during cold weather; swelling with redness or tenderness.
- **Urinary:** Frequency of urination, polyuria, nighttime urination (*nocturia*), urgency, burning or pain during urination, blood in the urine (*hematuria*), urinary infections, kidney or flank pain, kidney stones, ureteral colic, suprapubic pain, incontinence; in males, reduced caliber or force of the urinary stream, hesitancy, dribbling.
- **Genital:**
 - *Male:* Hernias, discharge from or sores on the penis, testicular pain or masses, scrotal pain or swelling, history of sexually transmitted infections and their treatments. Sexual interest (*libido*), function, satisfaction.
 - *Female:* Menstrual regularity, frequency, and duration of periods, amount of bleeding; bleeding between periods or after intercourse, dysmenorrhea, premenstrual tension. Menopausal symptoms, postmenopausal bleeding. Vaginal discharge, itching, sores, lumps, sexually transmitted infections and treatments. Sexual interest, satisfaction, any problems, including pain during intercourse (*dyspareunia*).
- **Musculoskeletal:** Muscle or joint pain, stiffness, arthritis, gout, backache. If present, describe location of affected joints or muscles, any swelling, redness, pain, tenderness, stiffness, weakness, or limitation of motion or activity; include timing of symptoms (e.g., morning or evening), duration, and any history of trauma. Neck or low back pain. Joint pain with systemic symptoms such as fever, chills, rash, anorexia, weight loss, or weakness.
- **Psychiatric:** Nervousness, tension, mood, including depression, memory change, suicidal ideation, suicide plans or attempts.
- **Neurologic:** Changes in mood, attention, or speech; changes in orientation, memory, insight, or judgment; headache, dizziness, vertigo, fainting, blackouts; weakness, paralysis, numbness or loss of sensation, tingling or “*pins and needles*,” tremors or other involuntary movements, seizures.
- **Hematologic:** Anemia, easy bruising or bleeding.
- **Endocrine:** Heat or cold intolerance, excessive sweating, excessive thirst (*polydipsia*), hunger (*polyphagia*), or urine output (*polyuria*).

Some experienced clinicians ask questions of the *Review of Systems* during the physical examination, asking about the ears, for example, as they examine them. If the patient has only a few symptoms, this combination can be efficient. If there are multiple symptoms, however, this can disrupt the flow

of both the history and the examination, and necessary note taking becomes awkward.

For sample documentation of the Review of Systems, see [Box 3-14. The Case of Patient MN](#), p. 93.

RECORDING YOUR FINDINGS

Recall that your goal is to produce a clear, concise, but comprehensive report that documents key findings and communicates your assessment in a succinct format to clinicians, consultants, and other members of the healthcare team (review [Box 1-20](#), Checklist to Ensure a Quality Clinical Record, pp. 31–32). In [Box 3-19](#), The Case of Patient MN, scrutinize the documentation of the health history information. Note the standard format of the clinical record from *Initial Information* including *Source and Reliability* to *Review of Systems*.

See the documentation of Patient MN's physical examination in the Recording Your Findings section of [Chapter 4](#), Physical Examination, pp. 132–133 and the summary statement, assessment, and plan in the Recording Your Findings section of [Chapter 5](#), Clinical Reasoning, Assessment, and Plan, p. 152.

Box 3-19. The Case of Patient MN: Health History

8/25/20 11:00 AM
MN, 54 years old, female

Source and Reliability

Self-referred; reliable.

Chief Complaint

“My head has been aching for the past 3 months.”

History of Present Illness

MN is a 54-year-old female with a remote history of intermittent headaches who states that her “head has been aching for the past 3 months.” She was in her usual state of health until 3 months prior to consultation when she started experiencing episodes of headache. These episodes occur on both sides of the front of her head without radiation elsewhere. They are described as throbbing, and mild to moderately severe in intensity (rated as 3 to 6 out of 10

in the 10-point pain scale). The headaches usually last 4–6 hours, started as one or two episodes a month but now average once a week. The episodes are usually related to stress. The headaches are relieved with sleep and placing a damp cool towel over her forehead. There is little relief from acetaminophen.

MN has missed work on several occasions because of associated nausea and occasional vomiting during the episodes. There are no associated visual changes, motor-sensory deficits, loss of consciousness, or paresthesia. She had headaches with nausea and vomiting beginning at age 15 years. These recurred throughout her mid-20s, then decreased to one every 2 or 3 months, and almost disappeared. She thinks her headaches may be like those in the past but wants to be sure because her mother had a headache just before she died of a stroke. She is concerned because her headaches interfere with her work and make her irritable with her family. She reports increased pressure at work from a demanding supervisor as well as being worried about her daughter. She eats three meals a day and drinks three cups of coffee a day and tea at night. Due to the increasing frequency of the headaches, she decided to come to the clinic today.

Allergies: Ampicillin causes rash. No environmental or food allergies

Medications: Acetaminophen, 1–2 tablets every 4–6 hours as needed.

Past Medical History

Childhood Illnesses: Measles, chickenpox. No scarlet fever or rheumatic fever.

Adult Illnesses: Medical: Pyelonephritis, 2016, with fever and right flank pain; treated with ampicillin; developed generalized rash with itching several days later; no recurrence of infection. Last dental visit 2 years ago. *Surgical:* Tonsillectomy, age 6; appendectomy, age 13. Sutures for laceration, 2012, after stepping on piece of glass. *Ob/Gyn:* G3P3 (3-0-0-3), with normal vaginal deliveries. Three living children. Menarche age 12. Last menses 6 months ago. *Psychiatric:* None.

Health Maintenance: Immunizations: Age-appropriate immunizations up to date as per immunization registry. *Screening tests:* Last Pap smear, 2018, normal. Mammograms, 2019, normal.

Family History

Father died at age 43 years in a train accident. Mother died at age 67 years from stroke; had varicose veins, headaches.

One brother, age 61 years, with hypertension, otherwise well; one brother, age 58 years, well except for mild arthritis; one sister—died in infancy of unknown cause.

Husband died at age 54 of heart attack.

Daughter, age 33 years, with migraine headaches, otherwise well; son, age 31 years, with headaches; son, age 27 years, well.

No family history of diabetes, heart or kidney disease, cancer, epilepsy, or mental illness.



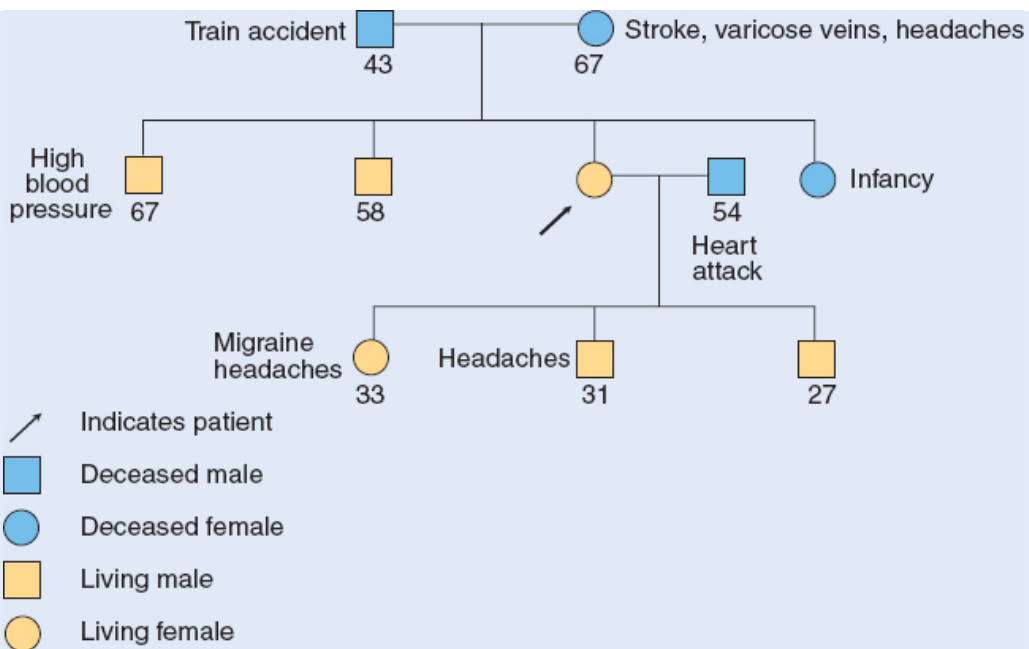

Personal and Social History

Born and raised in Las Cruces, was assigned female sex at birth, and currently identifies as female, finished high school, married at age 19 years. Worked as a salesclerk for 2 years, then moved with her husband to Española, had three children. Returned to work as a salesclerk 15 years ago to improve family finances. Children all married. Four years ago, her husband died suddenly of a heart attack, leaving little savings. MN has moved to a small apartment to be near daughter, Isabel. Isabel's husband, John, has an alcohol problem. MN's apartment is now a haven for Isabel and her two children, Kevin, age 6 years, and Lucia, age 3 years. MN feels responsible for helping them; she feels tense and nervous but denies feeling depressed. She has friends, but rarely discusses family problems: "I'd rather keep them to myself. I don't like gossip." During the FICA assessment, she reports being raised as a Catholic, but that she stopped attending church after the death of her husband. Although she states her faith is still important to her, she now describes having no faith community or spiritual support system. She feels this has contributed to her sense of anxiety and agrees to meet with a chaplain. She is typically up at 7:00 AM, works 9:00 AM to 5:30 PM, and eats dinner alone.

Exercise and diet: Gets little exercise. Diet high in carbohydrates.

Safety measures: Uses seat belt regularly. Uses sunblock. Medications kept in an unlocked medicine cabinet. Cleaning solutions in unlocked cabinet below sink. Handgun stored in unlocked dresser in bedroom.

Tobacco: About 1 pack of cigarettes per day since age 18 (36 pack-years).

Alcohol/drugs: Wine on rare occasions. No illicit drugs.

Sexual history: Little interest in sex, and not sexually active. Her deceased husband was her only sexual partner. No history of sexually transmitted infection. No concerns about HIV infection.

Review of Systems

General: Has gained 10 lb in the past 4 years.

Skin: No rashes or other changes.

Head, Eyes, Ears, Nose, Throat (HEENT): See *Present Illness*. *Head:* No history of head injury. *Eyes:* Reading glasses for 5 years, last checked 1 year ago. No symptoms. *Ears:* Hearing good. No tinnitus, vertigo, infections. *Nose, sinuses:* No hay fever, sinus trouble. *Throat* (or mouth and pharynx): No tooth pain or gum bleeding. *Neck:* No lumps, goiter, pain. No swollen glands. *Breasts:* No lumps, pain, discharge. *Respiratory:* No cough, wheezing, shortness of breath. *Cardiovascular:* No dyspnea, orthopnea, chest pain, palpitations. *Gastrointestinal:* Appetite good; no nausea, vomiting, indigestion. Bowel movement about once daily, though sometimes has hard stools for 2 to 3 days when especially tense; no diarrhea or bleeding. No pain, jaundice, gallbladder or liver problems. clinically *Urinary:* No frequency, dysuria, hematuria, or recent flank pain; occasionally loses urine when coughing. *Genital:* No vaginal or pelvic infections. No dyspareunia. *Peripheral vascular:* No history of phlebitis or leg pain. *Musculoskeletal:* Mild low backaches, often at the end of the workday; no radiation into the legs; used to do back exercises, but not now. No other joint pain. *Psychiatric:* No history of depression or treatment for psychiatric disorders. *Neurologic:* No fainting, seizures, motor or sensory loss. No memory problems. *Hematologic:* No easy bleeding or bruising. *Endocrine:* No known heat or cold intolerance. No polyuria, polydipsia.

Family History can be recorded as a diagram or a narrative. The diagram is more helpful for tracing genetic disorders although its use has declined due to the use of the EHR. The negatives from the family history should follow either format.

See the documentation of Patient MN's physical examination in the Recording Your Findings section of Chapter 4, Physical Examination, pp. 152–153.

MODIFICATION OF THE CLINICAL INTERVIEW FOR VARIOUS CLINICAL SETTINGS

You will encounter patients in a variety of clinical settings ranging from ambulatory clinics to inpatient wards to busy emergency rooms. So far we have discussed conducting health history interviews in ideal situations: quiet, with unlimited time, and with minimal distractions. As you may know, the realities of patient encounters are far from ideal. In this section, we will

focus on how to modify and tailor your health history taking in various clinical care sites.

Ambulatory Care Clinic

The clinic is probably one of the most ideal clinical settings for conducting a health history, especially for beginning clinicians as examination rooms tend to be quiet, private, and have minimal distractions. Patients are also most likely to be mobile and independent with CCs of low acuity such as a headache, skin rash, cough, or a sore throat. Patients may also provide clinical information more readily than hospitalized patients. Since patients are seen on a regular basis in the ambulatory setting, focus your information gathering not only on the CC (if there is one) but also chronic health issues and any changes to them since their last visit. You should also ask about routine health care maintenance, especially in an ambulatory setting with a primary care focus.

Emergency Care

The emergency department can be a daunting place to take a medical history, even for the experienced clinician because of the acuity of the patients, its fast pace, and its round-the-clock nature. You should ensure that your patient is clinically stable before initiating a detailed but focused interview (Fig. 3-3).⁴⁶ Ask about symptoms related to possible causes of the patient's problem to quickly rule out life-threatening illnesses.⁴⁷ Your information gathering may be intermittently interrupted (e.g., if the patient needs to be taken temporarily for testing) so that you may have to complete your interview at a later time.⁴⁶ In certain scenarios, patients may be incapable of providing information due to confusion or change in mental status. In these cases, you should obtain the health history from family members, caregivers, other clinicians, emergency medical providers, or the patient's clinical records if available.⁴⁸



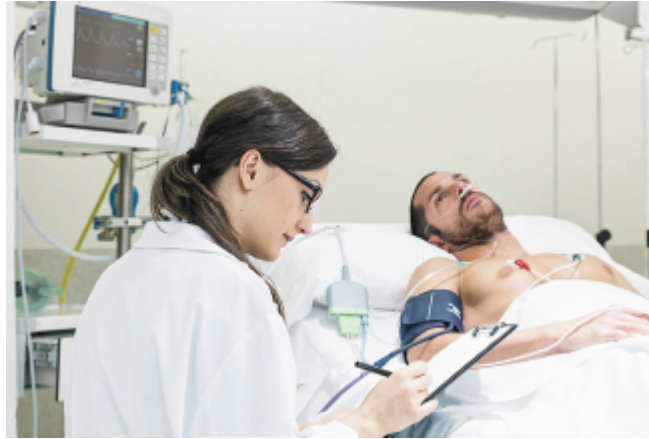

FIGURE 3-3. Modifying the health interview in an emergent clinical setting. (Used with permission from Shutterstock. By Santypan.)

Intensive Care Unit

The intensive care unit (ICU) setting has many unique challenges unlikely to be experienced in other clinical settings. The biggest obstacle you will face in gathering the health history in the ICU is that most of these patients have limited abilities to communicate due to their serious illness, altered mental states, medical sedation, ventilatory support, or a combination of these. Here, your clinical information will need to come from a family member, other clinicians, or prior documentations in the electronic health record.^{48,49} If this is your first time meeting the patient in the hospital, if possible, you should perform a comprehensive health history focused on the course of events that led to an intensive level of care. In addition, as part of their hand-off, prior clinicians should have documented the clinical events leading up to the ICU transfer from a regular hospital floor. If the patient is able to communicate, information gathering should also include how they wish to direct their care. This requires asking a series of questions regarding preferences about treatment as well as resuscitation and use of life-sustaining interventions if required.^{48,49}

Nursing Home

The first change you will notice in the nursing home is that the patients are called *residents*, as they live there temporarily or permanently.^{50,51} Residents may be undergoing rehabilitation with the goal of returning home after improvement and others may be long-term residents who are unable to live

independently in the community due to requirements of partial to full assistance for day-to-day tasks. Dementia, hearing loss, and vision loss are also common. You should always attempt to obtain history from the resident first. If you suspect that the patient may have cognitive dysfunction, you may need to confirm certain information with family or the clinical staff. Always include information as to how well they can care for themselves—their *activities of daily living (ADLs)* and *instrumental activities of daily living (IADLs)*. ADLs focus on basic needs like feeding, dressing, and toileting, while IADLs focus on independence in activities like grocery shopping, laundry, cooking, using a telephone, bills, or driving.⁵⁰ Getting a detailed history that covers not only medical but functional and social can be taxing on these frail residents. Do not feel pressured to get every part of the history on a single occasion. As the residents live in the facility, you can always return, even over the course of a few days, to get a more comprehensive history.⁵⁰

See Chapter 2, Interviewing, Communication, and Interpersonal Skills, regarding patients with cognitive impairment, pp. 62–63 and Chapter 9, Cognition, Behavior, and Mental Status, for discussion of its assessment, pp. 259–262.

Home

Clinical care at the patient’s home in the United States is provided primarily for chronically ill patients and those with chronic functional impairments that make it difficult to leave home without supportive devices or another person’s help (*homebound or home-limited status*).^{52,53} When obtaining the health history, try to focus on level of function. A patient’s ability to function at home has a profound impact on overall health status. Evaluate the environment. Upon entering a patient’s home, many environmental details become evident, including environmental hazards, level of cleanliness or upkeep, presence of available food, and medication status. It is also useful to know whether your patient has friends or family nearby who may be helpful resources for a variety of needs.⁵⁴

Table 3-1. Suggested Templates for Documenting the History of Present Illness

The following are suggestions on how to structure the History of Present Illness (HPI). The templates emphasize clarity of the story in the HPI as well as provide clues to the reader as to possible causes of the patient's problems. It is understood that variations of these suggested templates may occur. Examples for each template are also provided.

HPI Template (Basic—one chief complaint):

- Opening statement: Chief complaint in light of the patient's clinical context
- Elaborate description of the chief complaint
- Accompanying symptomatology
- Absent pertinent symptomatology
- Pertinent past medical history, family history, or social history
- Concluding statement: How the patient got to the care site

CC: "I have been having chest pain for the past 3 hours."

HPI: FS is a 58-year-old male with hypertension and 30-pack-year smoking history presenting with episodes of chest pain for the past 3 hours. He was in his usual state of health when 3 hours prior to consultation, he started to develop pain in the front of his chest while watching TV. He describes the initial episode of chest pain as sudden and unprecipitated, squeezing in quality, 7/10 in severity, and with radiation to the left arm. It lasted 1–2 minutes and was alleviated with rest. He has never experienced anything like this before. He had episodes with the same characteristics four more times. His most recent chest pain episode an hour ago was accompanied by mild shortness of breath and feeling flushed. There was no nausea, palpitation, diaphoresis, or headache. He was diagnosed with hypertension 2 years ago and is currently on hydrochlorothiazide. His father died at 48 years old from an apparent heart attack. Due to the recurrence of the episodes, he decided to drive to the hospital to seek help.

HPI Template (Chief complaint that represents a symptom of an exacerbation of the patient's chronic illness):

- Opening statement: Chief complaint in light of the patient's clinical context
- Description of condition and symptom control of the chronic illness
 - Diagnosis or symptom
 - When diagnosed
 - Complications
 - Treatments
 - Recent symptom control prior to this exacerbation
- Elaborate description of the chief complaint
- Accompanying symptomatology
- Absent pertinent symptomatology
- Pertinent past medical history, family history, or social history
- Concluding statement: How the patient got to the care site

CC: "I have had difficulty breathing since this morning."

HPI: AJ is a 28-year-old female with bronchial asthma presenting with shortness of breath since this morning. AJ was diagnosed with bronchial asthma at age 8 years and usually gets asthma attacks every 2–3 months triggered by exposure to allergens such as dust and smoke. Sometimes, changes in temperature also precipitate an attack. Each attack is characterized by sudden-onset shortness of breath described as "gasping for air." During attacks, she takes her bronchodilator inhaler and the attacks almost always subside. In

addition to the bronchodilator inhaler, she also uses a steroid inhaler. She is not on chronic systemic steroids. She has not been to the emergency room or intubated for her asthma attacks. This morning, while visiting a client at her home, she suddenly felt short of breath similar to prior asthma attacks. AJ said she felt like she was gasping for air and her breathing felt labored. She also noticed that her client has cats as pets. She excused herself so she could take her inhalers. After several attempts the shortness of breath persisted and actually became worse. She denies any fever, runny nose, palpitations, or chest pain. She asked her client to call emergency services and was promptly brought in via ambulance to the emergency room.

HPI Template (No chief complaint)

- Opening statement: Simple statement of the patient and medical problems
- Status report of the patient's chronic conditions/illnesses
 - Pertinent symptoms—present and absent
 - Current treatment and response
 - Prior relevant labs/studies
- Concluding statement: How the patient got to the care site

CC: "I am here for my checkup"

HPI: EL is a 72-year-old female with hypertension, osteoarthritis, and constipation presenting to the clinic for follow-up. She was last seen 3 months ago and today reports no complaints. She has hypertension diagnosed 12 years ago and controlled well on hydrochlorothiazide. She has not had any myocardial infarctions or strokes in the past. Her average blood pressure at home is approximately 110/80 mm Hg. She reports that she does not have any chest pain, palpitations, headaches, loss of consciousness, dizziness, or leg swelling.

She also has osteoarthritis diagnosed 10 years ago involving her shoulders and knees. She takes acetaminophen on occasion for pain with prompt relief. She also does yoga and tai chi at a local senior center and says that they also help with the pain. Her last lumbosacral x-ray, taken after her fall after slipping while trying to get on a bus 3 years ago, showed diffuse osteoarthritic changes. She reports that she has not fallen recently or had any pain elsewhere.

EL also has constipation and takes senna on occasion. She usually has regular bowel movements daily without any straining or blood in the stools. The patient was called in to come to the clinic for her regularly scheduled follow-up visit.

REFERENCES

1. Walker HK, Hall WD, Hurst JW. *Clinical Methods: The History, Physical, and Laboratory Examinations*. 3rd ed. Boston, MA: Butterworths; 1990.
2. Kurtz S, Silverman J, Benson J, et al. Marrying content and process in clinical method teaching: enhancing the Calgary-Cambridge guides. *Acad Med*. 2003;78(8):802–809.

3. Kurtz SM, Silverman J, Draper J, et al. *Teaching and Learning Communication Skills in Medicine*. Abingdon, Oxon, UK: Radcliffe Medical Press; 1998.
4. Kurtz SM, Silverman JD. The Calgary-Cambridge Referenced Observation Guides: an aid to defining the curriculum and organizing the teaching in communication training programmes. *Med Educ*. 1996;30(2):83–89.
5. Haidet P. Jazz and the ‘art’ of medicine: improvisation in the medical encounter. *Ann Fam Med*. 2007;5:164–169.
6. Wagner EH, Austin BT, Von Korff M. Organizing care for patients with chronic illness. *Milbank Q*. 1996;74:511–544.
7. Barrows HS, Pickell GC. *Developing Clinical Problem-Solving Skills: A Guide to More Effective Diagnosis and Treatment*. 1st ed. New York: W.W. Norton; 1991.
8. U.S. Preventive Services Task Force. Screening for depression: recommendations and rationale. *Ann Intern Med*. 2002;136(10):760–764.
9. Nebeker JR, Barach P, Samore MH. Clarifying adverse drug events: a clinician’s guide to terminology, documentation, and reporting. *Ann Intern Med*. 2004;140(10):795–801.
10. Barbara AM, Doctor F, Chaim G. Asking the right questions 2: talking about sexual orientation and gender identity in mental health, counselling and addiction settings. In: Canada: Centre for Addiction and Mental Health; 2007: Available at <https://www.rainbowhealthontario.ca/resources/asking-the-right-questions-2-talking-with-clients-about-sexual-orientation-and-gender-identity-in-mental-health-counselling-and-addiction-settings>. Accessed March 29, 2019.
11. Marcell AV, Burstein GR. Sexual and reproductive health care services in the pediatric setting. *Pediatrics*. 2017;140(5):e20172858.
12. Diamant AL, Schuster MA, McGuigan K, et al. Lesbians’ sexual history with men. *Arch Intern Med*. 1999;159(22):2730–2736.
13. Umberson D, Montez JK. Social relationships and health: a flashpoint for health policy. *J Health Soc Behav*. 2010;51 (Suppl):S54–S66.
14. Umberson D, Crosnoe R, Reczek C. Social relationships and health behavior across life course. *Annu Rev Sociol*. 2010;36:139–157.
15. Cohen S. Social relationships and health. *Am Psychol*. 2004;59(8):676–684.
16. Uchino, Bert N. *Social Support and Physical Health: Understanding the Health Consequences of Relationships*. NEW HAVEN, LONDON: Yale University Press; 2004. Available at www.jstor.org/stable/j.ctt1nq4mn. Accessed March 20, 2020.
17. Hossain M, Zimmerman C, Abas M, et al. The relationship of trauma to mental disorders among trafficked and sexually exploited girls and women. *Am J Public Health*. 2010;100:2442–2449.
18. Logan TK, Walker R, Hunt G. Understanding human trafficking in the United States. *Trauma Violence Abuse*. 2009;10:3–30.
19. Cyr MG, Wartman SA. The effectiveness of routine screening questions in the detection of alcoholism. *JAMA*. 1988;259:51–54.
20. Mayfield D, McLeod G, Hall P. The CAGE questionnaire: validation of a new alcoholism screening instrument. *Am J Psychiatry*. 1974;131(10):1121–1123.
21. Moyer VA; Preventive Services Task Force. Screening and behavioral counseling interventions in primary care to reduce alcohol misuse: U.S. preventive services task force recommendation

- statement. *Ann Intern Med*. 2013;159(3):210–218.
22. Ewing JA. Detecting alcoholism. The CAGE questionnaire. *JAMA*. 1984;252:1905–1907.
 23. Friedmann PD. Clinical practice. Alcohol use in adults. *N Engl J Med*. 2013;368:365–373.
 24. McCusker MT, Basquille J, Khwaja M, et al. Hazardous and harmful drinking: a comparison of the AUDIT and CAGE screening questionnaires. *QJM*. 2002;95(9):591–595.
 25. Institute NC. NCI dictionary of cancer terms. Available at <https://www.cancer.gov/publications/dictionaries/cancer-terms/def/pack-year>. Accessed April 2, 2019.
 26. Abuse NIOd. Screening for drug use in general medical settings. 2012.
 27. Smith PC, Schmidt SM, Allensworth-Davies D, et al. A single-question screening test for drug use in primary care. *Arch Intern Med*. 2010;170:1155–1160.
 28. Coverdale JH, Balon R, Roberts LW. Teaching sexual history-taking: a systematic review of educational programs. *Acad Med*. 2011;86:1590–1595.
 29. Shindel AW, Ando KA, Nelson CJ, et al. Medical student sexuality: how sexual experience and sexuality training impact U.S. and Canadian medical students' comfort in dealing with patients' sexuality in clinical practice. *Acad Med*. 2010;85:1321–1330.
 30. Rubin ES, Rullo J, Tsai P, et al. Best practices in North American pre-clinical medical education in sexual history taking: consensus from the summits in medical education in sexual health. *J Sex Med*. 2018;15(10):1414–1425.
 31. O'Keefe R, Tesar CM. Sex talk: what makes it hard to learn sexual history taking? (0742-3225 (Print)).
 32. Centers for Disease Control and Prevention. *A guide to taking a sexual history*. 2005. Available at <http://www.cdc.gov/lgbthealth/>. Accessed April 30, 2019.
 33. National LGBT Health Education Center. Taking Routine Histories of Sexual Health: A System-Wide Approach for Health Centers. The Fenway Institute, Fenway Health. Available at <https://www.lgbthealtheducation.org/publication/taking-routine-histories-of-sexual-health-a-system-wide-approach-for-health-centers/>. Published 2014. Accessed April 30, 2019.
 34. Samuel L, Zaritsky E. Communicating effectively with transgender patients. *Am Fam Physician*. 2008;78(5):648, 650.
 35. Puchalski C, Ferrell B. *Making Health Care Whole: Integrating Spirituality into Patient Care*. West Conshohocken, PA: Templeton Foundation Press; 2011.
 36. Banin LB, Suzart NB, Guimarães FAG, et al. Religious beliefs or physicians' behavior: what makes a patient more prone to accept a physician to address his/her spiritual issues? *J Relig Health*. 2014;53(3):917–928.
 37. Ehman JW, Ott BB, Short TH, et al. Do patients want physicians to inquire about their spiritual or religious beliefs if they become gravely ill? *Arch Intern Med*. 1999;159(15):1803–1806.
 38. King DE, Bushwick B. Beliefs and attitudes of hospital inpatients about faith healing and prayer. *J Fam Pract*. 1994;39(4):349–353.
 39. Kristeller JL, Sheedy Zumbrun C, Schilling RF. 'I would if I could': how oncologists and oncology nurses address spiritual distress in cancer patients. *Psychooncology*. 1999;8(5):451–458.

40. MacLean CD, Susi B, Phifer N, et al. Patient preference for physician discussion and practice of spirituality. *J Gen Intern Med*. 2003;18(1):38–43.
41. McCord G, Gilchrist VJ, Grossman SD, et al. Discussing spirituality with patients: a rational and ethical approach. *Ann Fam Med*. 2004;2(4):356–361.
42. Rasinski KA, Kalad YG, Yoon JD, et al. An assessment of US physicians' training in religion, spirituality, and medicine. *Med Teach*. 2011;33(11):944–945.
43. The GW Institute for Spirituality and Health. FICA Spiritual History Tool ©TM. Available at <https://smhs.gwu.edu/gwish/clinical/fica/spiritual-history-tool>. Published 2019. Accessed.
44. Saguil A, Phelps K. The spiritual assessment. *Am Fam Physician*. 2012;86(6):546–550.
45. Puchalski C, Romer AL. Taking a spiritual history allows clinicians to understand patients more fully. *J Palliat Med*. 2000;3(1):129–137.
46. Ellis G, Marshall T, Ritchie C. Comprehensive geriatric assessment in the emergency department. *Clin Interv Aging*. 2014;9:2033–2043.
47. Linzer M, Yang EH, Estes NA 3rd, et al. Diagnosing syncope. Part 1: value of history, physical examination, and electrocardiography. Clinical Efficacy Assessment Project of the American College of Physicians. *Ann Intern Med*. 1997;126(12):989–996.
48. Hamill-Ruth RJ, Marohn ML. Evaluation of pain in the critically ill patient. *Crit Care Clin*. 1999;15(1):35–54, v–vi.
49. Gelinas C, Fillion L, Puntillo KA. Item selection and content validity of the critical-care pain observation tool for non-verbal adults. *J Adv Nurs*. 2009;65(1):203–216.
50. King MS, Lipsky MS. Evaluation of nursing home patients. A systematic approach can improve care. *Postgrad Med*. 2000;107(2):201–204, 207–210, 215.
51. Kanter SL. The nursing home as a core site for educating residents and medical students. *Acad Med*. 2012;87(5):547–548.
52. Smith KL, Ornstein K, Soriano T, et al. A multidisciplinary program for delivering primary care to the underserved urban homebound: looking back, moving forward. *J Am Geriatr Soc*. 2006;54(8):1283–1289.
53. Ornstein KA, Leff B, Covinsky KE, et al. Epidemiology of the homebound population in the United States. *JAMA Intern Med*. 2015;175(7):1180–1186.
54. Josephson KR, Fabacher DA, Rubenstein LZ. Home safety and fall prevention. *Clin Geriatr Med*. 1991;7(4):707–731.

CHAPTER 4

Physical Examination

The Bates' suite offers these additional resources to enhance learning and facilitate understanding of this chapter:

- *Bates' Pocket Guide to Physical Examination and History Taking*, 9th edition
- *Bates' Visual Guide to Physical Examination*
- thePoint online resources, for students and instructors:
<http://thepoint.lww.com>

ROLE OF THE PHYSICAL EXAMINATION IN THE ERA OF TECHNOLOGY

Careful physical examination together with skilled health history taking have long been the cornerstones of clinical practice (Fig. 4-1). Historically, the patient's story and physical examination findings have been the primary means for discerning the causes of a patient's symptoms. This is often true today in emergencies and in resource-poor clinical settings.

The emergence of new resources and technologies has redefined clinical practice. They have enhanced and sometimes appeared to replace the classic clinical skills.^{1,2} Diagnostic technologies have expanded our ability to define anatomic and physiologic abnormalities and have deepened our clinical capabilities.¹ But, even these advanced surrogates should not replace careful physical examination to reach a diagnosis. Information from these technologies should be merged with findings from the physical examination if clinicians are to maximize diagnosis.³ Overreliance on tests can compromise patient care in the same way as overreliance on bedside evaluation.⁴ The

question is not whether physical examination alone is better than technology, but whether clinicians combining both approaches deliver better patient outcomes than using one approach alone.⁴

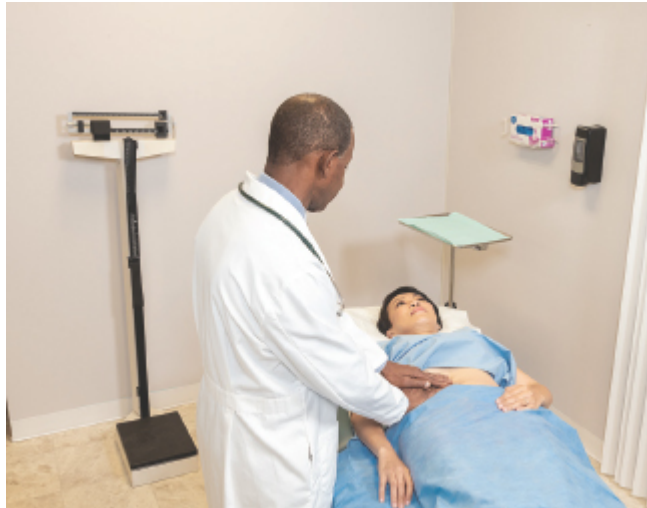

FIGURE 4-1. Art of the physical examination.

Recent studies have viewed the physical examination findings themselves as *diagnostic tests* and have begun to validate their value by identifying their test characteristics.^{5,6} Many of these physical examination signs are now assessed just like any other diagnostic test for their validity and power to rule in or rule out a disease.² Over time, the *rational clinical examination* is expected to improve diagnostic decision making, especially as national competencies and best teaching practices for physical examination skills become better understood.^{7,8} Meanwhile, the physical examination yields “the intangible benefits of more time spent . . . communicating with patients,”⁸ a unique therapeutic relationship, more accurate diagnoses, and more selective assessments and plans of care.^{2,7,9}

See [Chapter 7, Evaluating Clinical Evidence](#), pp. 194–200.

Chapter Content Guide

- Components of the Physical Examination
- Tools of the Trade
- Standard and Universal Precautions

- Sequence of the Adult Comprehensive Physical Examination
- Modification of the Physical Examination for Various Patient Situations
- Recording Your Findings

DETERMINING SCOPE OF THE PHYSICAL EXAMINATION: COMPREHENSIVE OR FOCUSED?

The decision to perform a comprehensive or focused physical examination depends on many factors including the patient's concerns, the information you have gathered from the interview, and time. The *comprehensive examination* is a basic “head-to-toe-examination” but does more than assess body systems. It is a source of fundamental and personalized knowledge about the patient that strengthens the clinician–patient relationship. Most people seeking care have specific worries or symptoms. The comprehensive examination provides a more complete basis for assessing these concerns and answering patient questions. For the *focused examination*, you will select the methods relevant to a thorough assessment of the targeted problem. The patient's symptoms, age, and health history help determine the scope of the focused examination, as does your knowledge of disease patterns.

The diagnostic reasoning that underlies and guides clinical decisions is discussed in Chapter 5, Clinical Reasoning, Assessment, and Plan, pp. 136–144.

Comprehensive Adult Physical Examination

Before you begin the adult physical examination, take time to prepare for the tasks ahead (Box 4-1). Think through your approach to the patient, your professional demeanor, and how to make the patient feel comfortable and relaxed. Review the measures that promote the patient's physical comfort and make any adjustments needed in the environment.

See Chapter 25, Children: Infancy through Adolescence, for the comprehensive pediatric examination, pp. 945–948.

Box 4-1. Steps in Beginning the Physical Examination

1. Reflect on your approach to the patient.
2. Adjust the lighting and the environment.
3. Check your equipment.
4. Make the patient comfortable.
5. Observe standard and universal precautions.
6. Choose the sequence, scope, and positioning of examination.

Reflect on Your Approach to the Patient.

As you greet the patient, identify yourself as a student. Appear calm and organized even when you feel inexperienced. It is common to forget part of the examination, especially at first. Simply examine that area out of sequence. It is not unusual to go back to the patient later and ask to check one or two items that you might have overlooked.

Beginners need to spend more time than seasoned clinicians on selected portions of the examination, such as the funduscopic examination or cardiac auscultation. To avoid alarming the patient, warn the patient ahead of time by saying, for example, *“I would like to spend extra time listening to your heart and the heart sounds, but this doesn’t mean I hear anything wrong.”*

Many patients view the physical examination with some anxiety. They feel vulnerable, physically exposed, apprehensive about possible pain, and uneasy about what the clinician may find. At the same time, they appreciate your concern about their health and respond to your attention. With this in mind, *the skillful clinician is thorough without wasting time, systematic but flexible and gentle, yet not afraid to cause discomfort should this be required.* The skillful clinician examines each region of the body, and at the same time senses the whole patient, notes the wince or worried glance, and shares information that calms, explains, and reassures.

As a beginner, avoid interpreting your findings. You do not have the final responsibility for the patient, and your views may be premature or wrong. As you grow in experience and responsibility, sharing findings will become more appropriate. If the patient has specific concerns, discuss them with your teachers. At times, you may discover abnormalities such as an ominous mass

or a deep ulceration. Always avoid showing distaste, alarm, or other reactions that may be negatively perceived by the patient.

Adjust the Lighting and the Environment.

Several environmental factors affect the caliber of your examination. For the best results, it is important to “set the stage” so that both you and the patient are comfortable. Awkward positioning makes assessing physical findings more difficult for both you and the patient. Take the time to adjust the bed to a convenient height (but be sure to lower it when finished), and ask the patient to move toward you, turn over, or shift position whenever this makes the examination of selected areas of the body easier.

Good lighting and a quiet environment are keys for successful patient encounters but may be hard to arrange. Do the best you can. Make sure that the patient can adequately see you and that you can see the patient during the interview. Turn on the overhead or bedside light sources or open curtains and blinds to ensure adequate visualization for the physical examination. If needed, use an additional source such as a penlight for more focused and directed lighting of a body part such as the mouth or looking for neck vein distention. If a television interferes with auscultating heart sounds, politely ask the nearby patient to lower the volume, and remember to thank the patient as you leave.

Check Your Equipment.

Equipment necessary for performing the physical examination are shown in [Box 4-2](#). Additional equipment and supplies for specialized examination are also listed.

Box 4-2. Tools of the Trade: Instruments and Supplies for the Physical Examination

- **Stethoscope (A)** with the following characteristics:
 - Ear tips that fit snugly and painlessly. To get this fit, choose ear tips of the proper size, align the earpieces with the angle of your ear canals, and adjust the spring of the connecting metal band to a comfortable tightness.
 - Thick-walled tubing as short as feasible to maximize the transmission of sound: ~30 cm (12 in), if possible, and no longer than 38 cm (15 in)
 - A bell and a diaphragm with a good change over mechanism
- **Sphygmomanometer (B)**

- **Ophthalmoscope (C)**
- **Visual acuity card or chart (D)**
- **Otoscope (E).** If you are examining children, the otoscope should allow pneumatic otoscopy.
- **Tuning forks (F),** 128 Hz and 256 Hz
- **Thermometer (G)**
- **Neurologic reflex or percussion hammer (H)**
- **Vaginal speculum (I)**
- **Dermoscope (J)**
- Sampling equipment for cytologic and bacteriologic studies
- Cotton swabs, safety pins, or other disposable objects for testing light touch sensation and two-point discrimination
- Tongue depressor
- Ruler or a flexible tape measure, preferably marked in centimeters
- Disposable face mask
- Disposable gown
- Gloves and lubricant for oral, vaginal, and rectal examinations
- Light source
- A timepiece with second hand (timer)
- Hand sanitizer
- Paper and pen or pencil
- Handheld ultrasound
- Access via desktop or laptop computer to the electronic health record



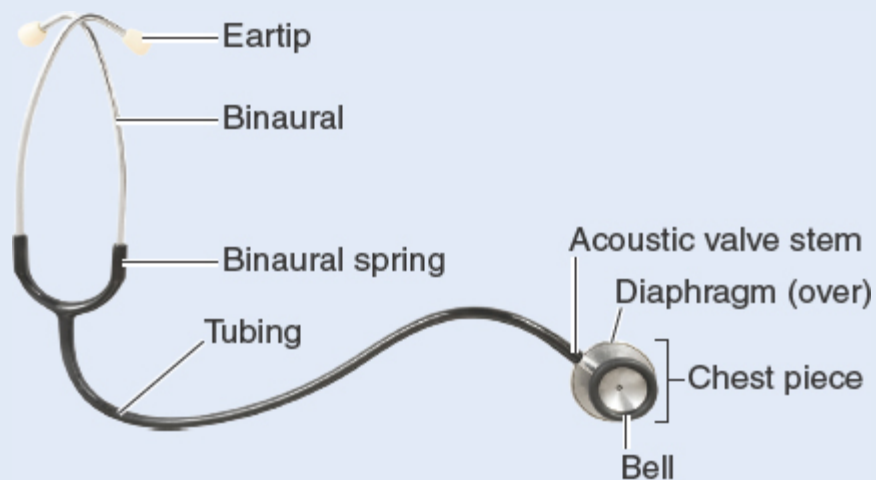

A. Stethoscope and parts.



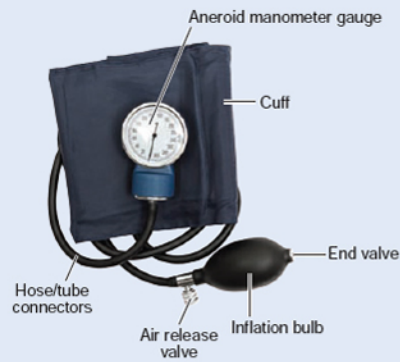

B. Aneroid sphygmomanometer and parts.



C. Ophthalmoscope and parts.



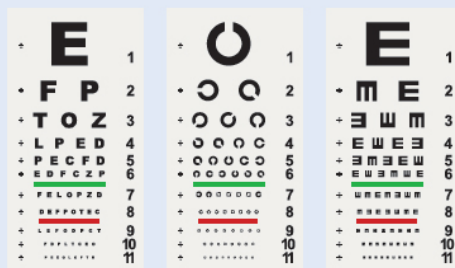

D. Snellen chart.



E. Otoscope and parts.



F. Tuning forks and parts.



G. Thermometers.



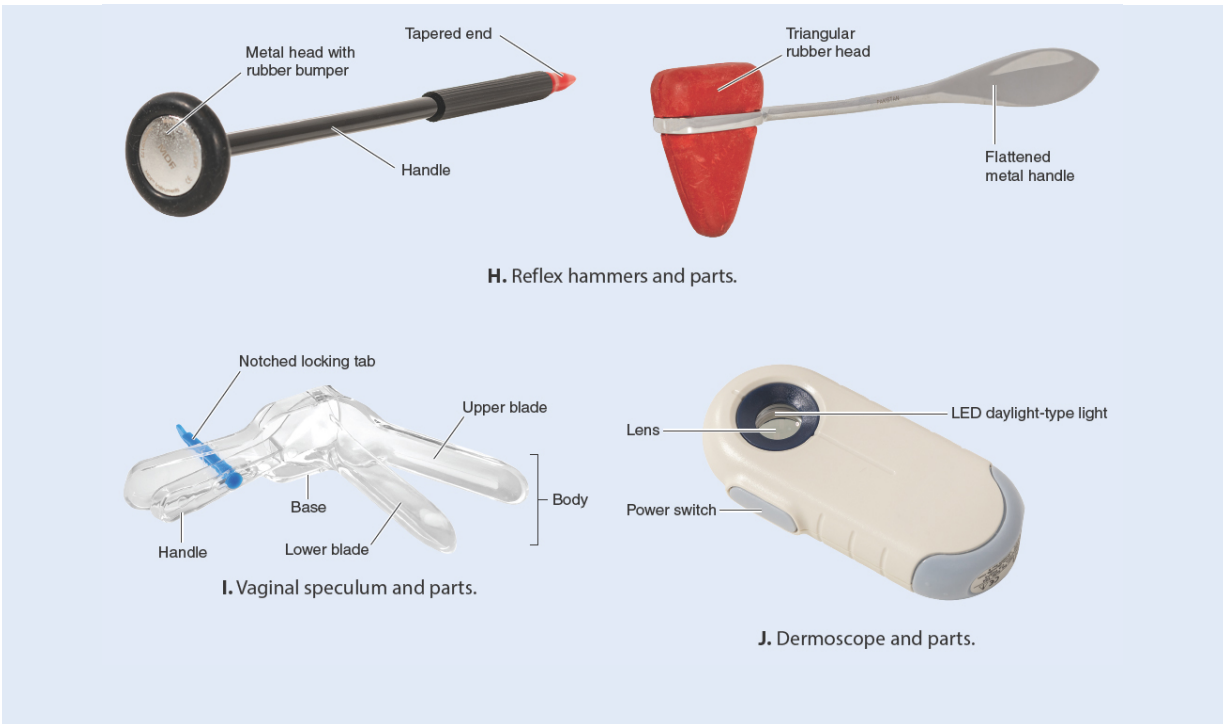

Source of images A–G, I: Used with permission from Shutterstock. A, by Paul Maguire; B, by LeventeGyori; D, by tuulijumala; F, by Duntrune Studios; G, by doomu; I, by New Africa.

Make the Patient Comfortable

Ensuring Patient Privacy and Comfort. Your access to the patient's body is a unique and time-honored privilege of your role as a clinician. Showing sensitivity to privacy and patient modesty must be ingrained in your professional behavior and conveys respect for the patient's vulnerability. Close nearby doors, draw the curtains in the hospital or examining room, and wash your hands carefully before the examination begins.

During the examination, be aware of the patient's feelings and any discomfort. Respond to the patient's facial expressions and even ask, "*Are you okay?*" or "*Is this painful?*" to elicit unexpressed worries or sources of pain. Adjusting the angle of the bed or examining table, rearranging the pillows, or adding blankets for warmth demonstrates that you are attentive to the patient's well-being.

Positioning and Draping the Patient. Properly positioning your patient will aid greatly in examining each region of the body and assist your physical comfort as examiner. [Box 4-3](#) shows patient positions during the physical examination and selected procedures (e.g., indwelling catheter

insertion, administration of rectal medications, or performing a Pap smear). It also shows how to adjust the bed and patient position for different examinations or procedures.

Box 4-3. Common Patient Positioning for Physical Examinations and Procedures



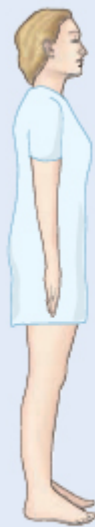

A. Standing.



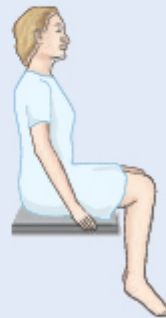

B. Sitting.



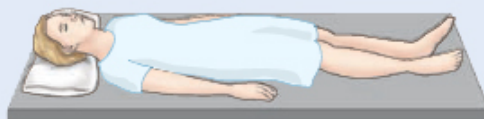

C. Supine.



D. Prone.



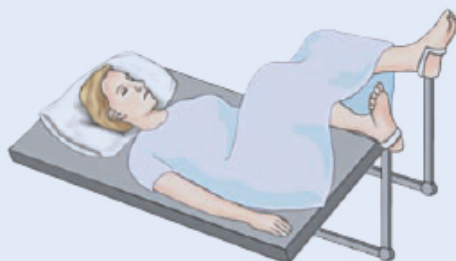

E. Lithotomy.



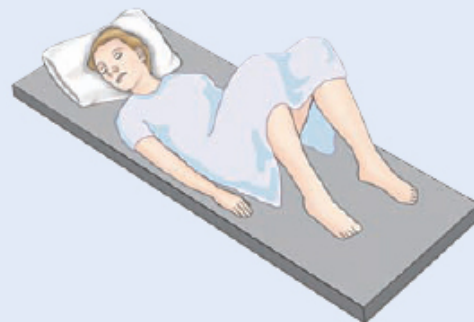

F. Dorsal recumbent.



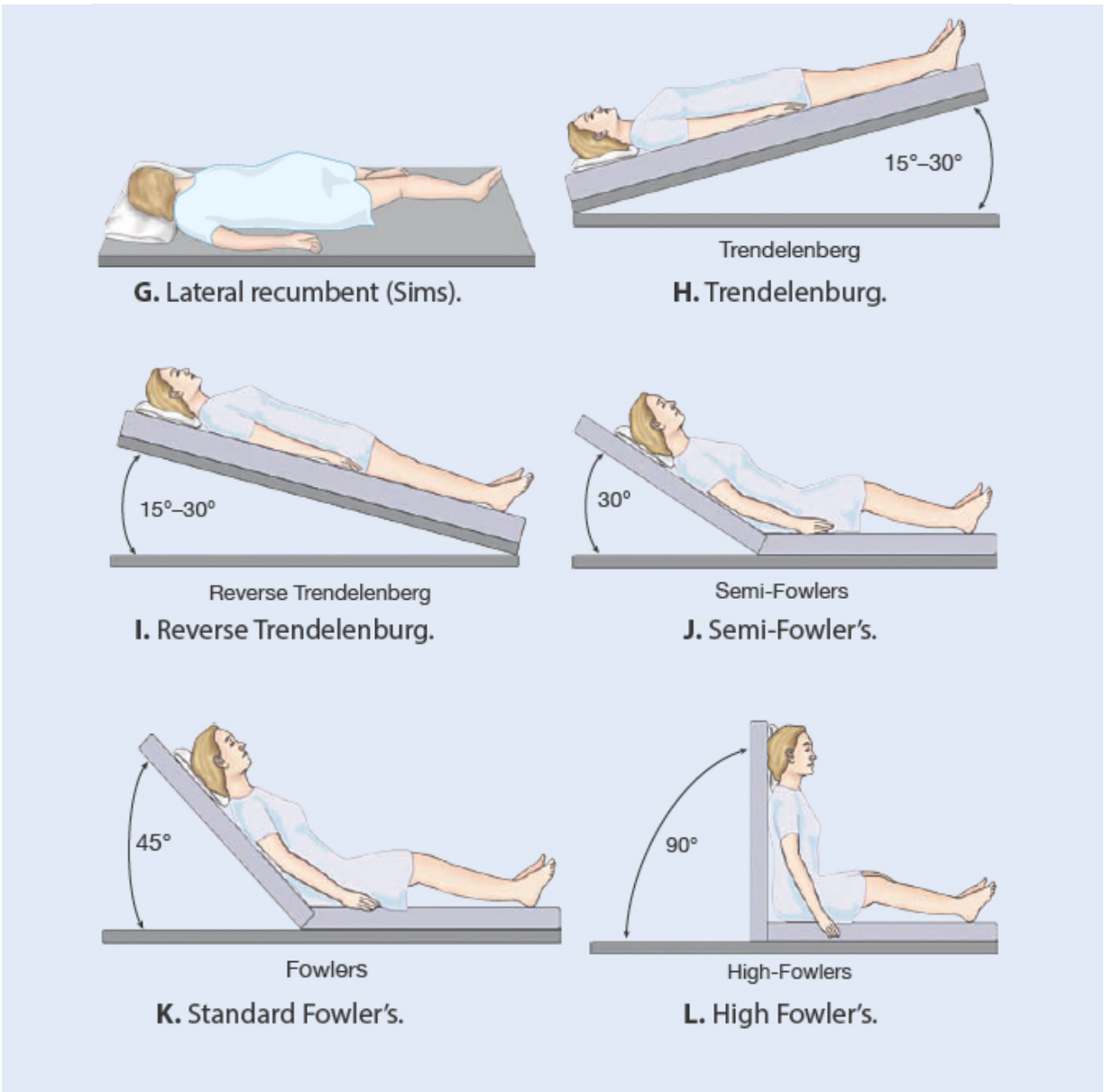

Source of images A–G: Modified from Taylor C et al. *Fundamentals of Nursing: The Art and Science of Person-Centered Care*. 8th ed. Wolters Kluwer; 2015, Figs. 25-2-1 through 25-2-7. Note: The patient drape has been omitted from the images to show body positioning.

As you learn each segment of the examination in the chapters ahead, you will also acquire the proper technique of draping a patient with the gown or a draw sheet ([Box 4-4](#)). Your task is to visualize one area of the body at a time, maximizing patient comfort without compromising your diagnostic goals.

Box 4-4. Tips for Draping the Patient

- Thoughtful draping preserves the patient's modesty and helps you focus on the area being examined.
- With the patient sitting, for example, untie the gown in back to better listen to the lungs.
- For the breast examination, with the patient supine, uncover the right breast but keep the left chest draped. Drape the right chest again, then uncover the left chest and proceed to examine the left breast and heart.
- For the abdominal examination, only the abdomen should be exposed. Adjust the gown to cover the chest and place the sheet or drape at the inguinal level. To help the patient prepare for potentially awkward segments of the examination, briefly describe your plans before starting, for example, *"Now I am going to move your gown so I can check the pulse in your groin area,"* or *"Because you mentioned irritation, I am going to inspect your perirectal area."*

Providing Courteous Clear Instructions. Make sure your instructions to the patient at each step in the examination are courteous and clear. For example, "I would like to examine your heart now, so please lie down," or "Now I am going to check your abdomen." Let the patient know if you anticipate embarrassment or discomfort.

Keeping the Patient Informed. As you proceed with the examination, talk with the patient to see if he or she wants to know about your findings. Is the patient curious about the lung findings or your method for assessing the liver or spleen?

Concluding the Examination. When you have completed the examination, consider telling the patient your general impressions and what to expect next once your knowledge and skills advance. For hospitalized patients, make sure the patient is comfortable and rearrange the immediate environment to the patient's satisfaction. **Be sure to lower the bed to avoid risk of falls and raise the bedrails.** As you leave, wash your hands, clean your equipment, and dispose of any waste materials.

Observe Standard and Universal Precautions.

The Centers for Disease Control and Prevention (CDC) has issued several guidelines to protect patients and examiners from the spread of infectious disease. All clinicians examining patients are advised to study and observe these precautions at the CDC websites. Advisories for standard and methicillin-resistant *Staphylococcus aureus* (MRSA) precautions and for universal precautions are summarized below.^{10–14}

Standard and MRSA Precautions. Standard precautions are based on the principle that all blood, body fluids, secretions, excretions (except sweat), nonintact skin, and mucous membranes may contain transmissible infectious agents. Standard precautions apply to all patients in any setting. They include hand hygiene (Fig. 4-2); use of personal protective equipment (gloves; gowns; and mouth, nose, and eye protection) (Fig. 4-3); safe injection practices; safe handling of contaminated equipment or surfaces; respiratory hygiene and cough etiquette; patient isolation criteria; and precautions relating to equipment, toys, solid surfaces, and laundry handling. White coats, scrub suits, and stethoscopes also harbor bacteria and should be cleaned frequently.^{15,16} Because hand hygiene practices have been shown to reduce the transmission of multidrug-resistant organisms, especially MRSA and vancomycin-resistant enterococcus (VRE),¹⁰ the CDC hygiene recommendations are reproduced in Box 4-5.



FIGURE 4-2. Observing proper standard precaution with handwashing.

Box 4-5. CDC Recommendations for Hand Hygiene

Use an Alcohol-Based Hand Sanitizer	Wash with Soap and Water
<ul style="list-style-type: none"> ▪ Immediately before touching a patient ▪ Before performing an aseptic task (e.g., placing an indwelling device) or handling invasive medical devices ▪ Before moving from work on a soiled body site to a clean body site on the same patient 	<ul style="list-style-type: none"> ▪ When hands are visibly soiled ▪ After caring for a person with known or suspected infectious diarrhea ▪ After known or suspected exposure to spores (e.g., <i>Bacillus anthracis</i>, <i>Clostridioides difficile</i> outbreaks)

- After touching a patient or the patient's immediate environment
- After contact with blood, body fluids, or contaminated surfaces
- Immediately after glove removal

Source: CDC. *Introduction to Hand Hygiene*. April 29, 2019. Available at <https://www.cdc.gov/handhygiene/providers/index.html>. Accessed May 10, 2019.



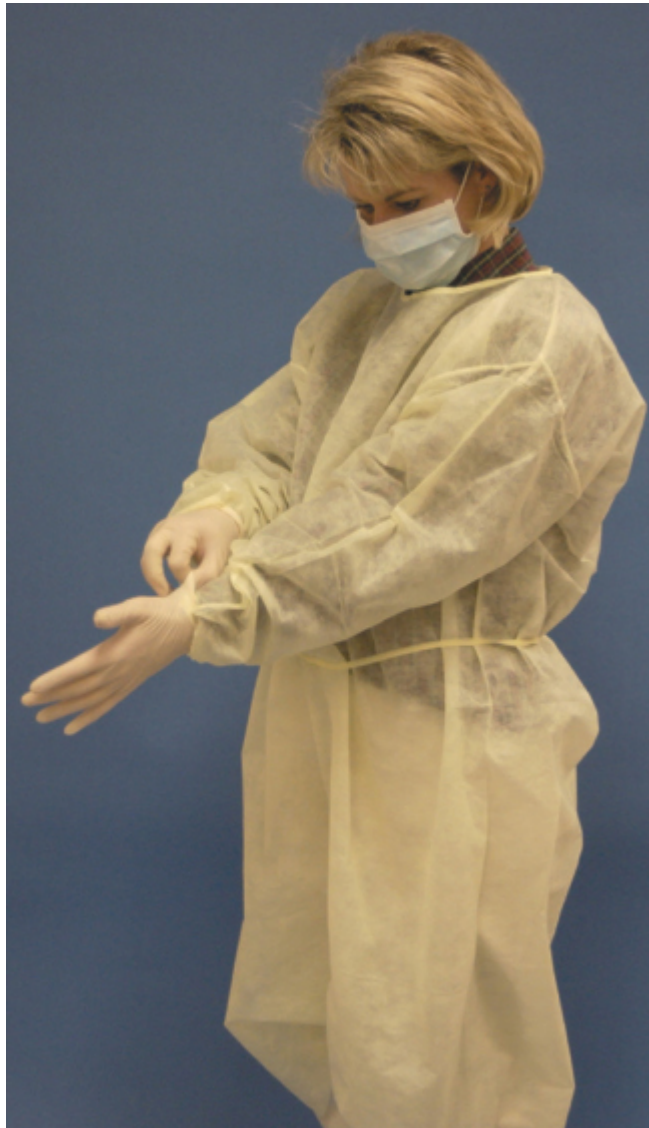

FIGURE 4-3. Personal protective equipment (PPE).

Universal Precautions. Universal precautions are a set of guidelines designed to prevent parenteral, mucous membrane, and noncontact exposures

of health care workers to bloodborne pathogens, including HIV and Hepatitis B virus (HBV). Immunization with the HBV vaccine for health care workers with exposure to blood is an important adjunct to universal precautions (Box 4-6). The following fluids are considered potentially infectious: all blood and other body fluids containing visible blood, semen, and vaginal secretions and cerebrospinal, synovial, pleural, peritoneal, pericardial, and amniotic fluids. Protective barriers include gloves, gowns, aprons, masks, and protective eyewear. All health care workers should follow the precautions for safe injections and prevention of injury from needlesticks, scalpels, and other sharp instruments and devices. Report to your health service immediately if such injury occurs.

Box 4-6. Transmission-Based Precautions in Patient Care Facilities

Type of Precaution	Description	Type of Personal Protective Equipment Required			
		Gloves	Gown	Mask	Respirator Mask
Contact precautions	Conditions that can be contracted through touching or contact such as MRSA and <i>C. difficile</i> .	✓	✓		

Droplet precautions	Conditions that can be spread through contact with secretions from the mouth, nose, and lungs, especially when a patient coughs or sneezes. Droplets usually travel only ~3 ft. (e.g., influenza, whooping cough); COVID-19 droplets can travel up to 6 ft.	✓	✓	✓
Airborne precautions	Conditions that can spread through the air over long distances such as tuberculosis and chickenpox. Patients are also placed in a <i>negative pressure room</i> designed to prevent the air from flowing into the hallways.	✓	✓	✓
Reverse isolation	To protect the patient from any germs the staff or visitors are carrying. Patients who have a decreased immune system, usually from chemotherapy, may be placed in reverse isolation.	✓	✓	✓

Source: CDC. *Guideline for Isolation Precautions: Preventing Transmission of Infectious Agents in Healthcare Settings* (2007). Updated November 14, 2018. Available at <https://www.cdc.gov/infectioncontrol/pdf/guidelines/isolation-guidelines-H.pdf>. Accessed April 4, 2019.

Choose the Sequence, Scope, and Positioning of Examination

Cardinal Techniques of Examination. As you begin the examination, study the four cardinal techniques of examination. Plan your sequence and scope of examination and how you will position the patient.

The physical examination relies on four classic techniques: inspection, palpation, percussion, and auscultation (Box 4-7). You will learn in later chapters about additional maneuvers that are important in amplifying physical diagnosis, such as having the patient lean forward to better detect the murmur of aortic regurgitation or balloting the patella to check for joint effusion.

Box 4-7. Cardinal Techniques of Examination

Technique	Description
Inspection	Close observation of the details of the patient's appearance, behavior, and movement such as facial expression, mood, body habitus and conditioning, skin conditions such as petechiae or ecchymoses, eye movements, pharyngeal color, symmetry of thorax, height of jugular venous pulsations, abdominal contour, lower extremity edema, and gait.

Palpation	Tactile pressure from the palmar fingers or fingerpads to assess areas of skin elevation, depression, warmth, or tenderness, lymph nodes, pulses, contours and sizes of organs and masses, and crepitus in the joints.
Percussion	Use of the striking or <i>plexor finger</i> , usually the third, to deliver a rapid tap or blow against the distal <i>pleximeter finger</i> , usually the distal third finger of the left hand laid against the surface of the chest or abdomen, to evoke a sound wave such as resonance or dullness from the underlying tissue or organs. This sound wave also generates a tactile vibration against the pleximeter finger.
Auscultation	Use of the diaphragm and bell of the stethoscope to detect the characteristics of heart, lung, and bowel sounds, including location, timing, duration, pitch, and intensity. For the heart, this involves sounds from closure of the four valves, extra sounds from blood flow into the atria and ventricles, and murmurs. Auscultation also permits detection of bruits or turbulence over arterial vessels.





Sequence of Examination. The key to a thorough and accurate physical examination is developing a systematic sequence of examination. Organize your comprehensive or focused examination around three general goals:

- Maximize the patient's comfort.
- Avoid unnecessary changes in position.
- Enhance clinical efficiency.



We recommend examining the patient from the patient's right side, moving to the opposite side or foot of the bed or examining table as necessary. This is the standard position for the physical examination and has several advantages compared with the left side: Estimates of jugular venous pressure are more reliable, the palpating hand rests more comfortably on the apical impulse, the right kidney is more frequently palpable than the left, and examining tables are frequently positioned to accommodate a right-handed approach.

Students who are left-hand dominant are encouraged to adopt right-sided positioning if possible, even it may seem awkward. The left hand can still be used for percussing or for holding instruments such as the otoscope or reflex hammer. Review the proposed physical examination sequence in [Box 4-8](#), which meets the three goals of patient comfort, minimal changes in positioning, and efficiency.

Box 4-8. Physical Examination: Suggested Sequence and Positioning

 <ul style="list-style-type: none"> • General survey • Vital signs • Skin: upper torso, anterior and posterior • Head and neck, including thyroid and lymph nodes • <i>Optional</i>: nervous system (mental status, cranial nerves, upper extremity motor strength, bulk, tone, cerebellar function) • Thorax and lungs • Breasts • Musculoskeletal as indicated: upper extremities 	<ul style="list-style-type: none"> • <i>Optional</i>: skin—lower torso and extremities • Nervous system: lower extremity motor strength, bulk, tone, sensation; reflexes; Babinski reflex
 <ul style="list-style-type: none"> • Cardiovascular, including jugular venous pressure (JVP), carotid upstrokes and bruits, point of maximal impulse (PMI), S₁, S₂; murmurs, extra sounds 	 <ul style="list-style-type: none"> • Musculoskeletal, as indicated • <i>Optional</i>: skin, anterior and posterior • <i>Optional</i>: nervous system, including gait • <i>Optional</i>: musculoskeletal, comprehensive
 <ul style="list-style-type: none"> • Cardiovascular, for S₃ and murmur of mitral stenosis 	 <ul style="list-style-type: none"> • <i>Women</i>: pelvic and rectal examination
 <ul style="list-style-type: none"> • Cardiovascular, for murmur of aortic insufficiency 	 <ul style="list-style-type: none"> • <i>Men</i>: prostate and rectal examination
 <ul style="list-style-type: none"> • <i>Optional</i>: thorax and lungs—anterior • Breasts and axillae • Abdomen • Peripheral vascular 	

Key to the Symbols for the Patient's Position

 Sitting	 Lying supine
 Lying supine, with head of bed raised 30 degrees	 Standing
 Same, turned partly to left side	 Lying supine, with hips flexed, abducted, and externally rotated, and knees flexed (lithotomy position)
 Sitting, leaning forward	 Lying on the left side (left lateral decubitus)

Each symbol pertains until a new one appears. Two symbols separated by a slash indicate either or both positions.

In a comprehensive examination, in general, move from head to toe. Avoid examining the patient's feet, for example, before checking the face or mouth. You will quickly see that some segments of the examination are best assessed when the patient is sitting, such as examination of the head and neck and the thorax and lungs, whereas others are best obtained with the patient supine, such as the cardiovascular and abdominal examinations.

See Box 4-3 for positioning patients during the physical examination, pp. 119–120.

As you review the following pages, note that clinicians vary in where they place different segments of the examination, especially examinations of the musculoskeletal system and the nervous system. Some of these options are indicated in red in the right-hand column. Suggestions for patient positioning

during the different segments of the examination are also indicated in the right-hand column in red.

With practice, you will develop your own sequence of examination, keeping the need for thoroughness and patient comfort in mind. At first, you may need notes to remind you what to look for, but over time, this sequence will become habitual and remind you to return to segments of the examination you may have skipped, helping you to be complete.

HEAD-TO-TOE PHYSICAL EXAMINATION

General Survey

Observe the patient's general state of health, build, and sexual development. Obtain the patient's height and weight. Note posture, motor activity, and gait; dress, grooming, and personal hygiene; and any odors of the body or breath. Watch the patient's facial expressions and note manner, affect, and reactions to people and the environment. Listen to the patient's speech and note the state of awareness or level of consciousness.

Close observation begins at the outset of the patient encounter and continues throughout the history and physical examination.

Vital Signs

Measure the blood pressure. Count the pulse and respiratory rate. If indicated, measure the body temperature.

The **patient is sitting** on the edge of the bed or examining table. Stand in front of the patient, moving to either side as needed.

Skin

Observe the skin of the face and its characteristics. Assess skin moisture or dryness and temperature. Identify any lesions, noting their location, distribution, arrangement, type, and color. Inspect and palpate the hair and

nails. Study both surfaces of the patient's hands. Continue your assessment of the skin as you examine the other body regions.

Head, Eyes, Ears, Nose, Throat

Head: Examine the hair, scalp, skull, and face. **Eyes:** Check visual acuity and screen the visual fields. Note the position and alignment of the eyes. Observe the eyelids and inspect the sclera and conjunctiva of each eye. With oblique lighting, inspect each cornea, iris, and lens. Compare the pupils, and test their reactions to light. Assess the extraocular movements. With an ophthalmoscope, inspect the ocular fundi. **Ears:** Inspect the auricles, canals, and drums. Check auditory acuity. If acuity is diminished, check lateralization (Weber test) and compare air and bone conduction (Rinne test). **Nose and sinuses:** Examine the external nose; using a light and a nasal speculum, inspect the nasal mucosa, septum, and turbinates. Palpate for tenderness of the frontal and maxillary sinuses. **Throat (or mouth and pharynx):** Inspect the lips, oral mucosa, gums, teeth, tongue, palate, tonsils, and pharynx. You may wish to assess the cranial nerves during this portion of the examination.

The room should be darkened for the ophthalmoscopic examination. This promotes pupillary dilation and improved visibility of the fundi.

Neck

Inspect and palpate the cervical lymph nodes. Note any masses or unusual pulsations in the neck. Feel for any deviation of the trachea. Observe the sound and effort of the patient's breathing. Inspect and palpate the thyroid gland.

Move behind the sitting patient to feel the thyroid gland and to examine the back, posterior thorax, and lungs.

Back

Inspect and palpate the spine and muscles of the back. Observe shoulder height for symmetry.

Posterior Thorax and Lungs

Inspect and palpate the spine and muscles of the *upper* back. Inspect, palpate, and percuss the chest. Identify the level of diaphragmatic dullness on each side. Listen to the breath sounds; identify any adventitious (or added) sounds, and, if indicated, listen to the transmitted voice sounds (see p. 127).

A Note on the Musculoskeletal System.

By this time, you have made preliminary observations of the musculoskeletal system. You have inspected the hands and surveyed the upper back. If indicated, *with the patient still sitting*, examine the hands, arms, shoulders, neck, and temporomandibular joints. Inspect and palpate the joints and check their range of motion. You may choose to examine upper extremity muscle bulk, tone, strength, and reflexes at this time, or wait until later.

Breasts and Axillae

In a woman, inspect the breasts with the arms relaxed, then elevated, and then with the hands pressed on the hips. In either sex, inspect the axillae and feel for the axillary nodes.

The patient is still sitting. Move to the front again.

Palpate the breasts, while at the same time continuing your inspection.

The patient position is supine. Ask the patient to lie down. You should stand at the *right side* of the patient's bed.

Anterior Thorax and Lungs

Inspect, palpate, and percuss the chest. Listen to the breath sounds, any adventitious sounds, and, if indicated, transmitted voice sounds.

Cardiovascular System

Observe the jugular venous pulsations and measure the jugular venous pressure in relation to the sternal angle. Inspect and palpate the carotid pulsations. Listen for carotid bruits.

Elevate the head of the examining table or bed to –30 degrees for the cardiovascular examination, adjusting as necessary to see the jugular venous pulsations.

Inspect and palpate the precordium. Note the location of the apical impulse. Attempt to note its diameter, amplitude, and duration. Listen at each auscultatory area with the diaphragm of the stethoscope. Listen at the apex and the lower sternal border with the bell. Listen for the first and second heart sounds and for physiologic splitting of the second heart sound. Listen for any abnormal heart sounds or murmurs.

If indicated, ask the patient to roll partly onto the left side while you listen at the apex for an S₃ or **mitral stenosis**. The patient should sit, lean forward, and exhale while you listen for the murmur of *aortic regurgitation*.

Abdomen

Inspect, auscultate, then percuss the abdomen. Palpate lightly, then deeply. Assess the liver and spleen by percussion and then palpation. Attempt to palpate the kidneys. Try to palpate the aorta and its pulsations. If you suspect inflammation of the kidney from infection, percuss posteriorly over the costovertebral angles (CVAs).

Lower the head of the bed to the flat position. The patient should be supine.

Lower Extremities

Examine the legs, assessing three systems while the patient is still supine. Each of these three systems can be further assessed when the patient stands.

- *Peripheral vascular system.* Palpate the femoral pulses and, if indicated, the popliteal pulses. Palpate the inguinal lymph nodes. Inspect for lower extremity edema, discoloration, or ulcers. Palpate for pitting edema. Inspect for varicose veins.

The patient is supine.

- *Musculoskeletal system.* Note any deformities or enlarged joints. If indicated, palpate the joints, check their range of motion, and, if necessary, perform any special maneuvers.
- *Nervous system.* Assess lower extremity muscle bulk, tone, and strength; also assess sensation and reflexes. Observe any abnormal movements. Observe the patient's gait and ability to walk heel-to-toe, walk on the toes, walk on the heels. Do a Romberg test.
- *Musculoskeletal system.* Examine the alignment of the spine and its range of motion, the alignment of the legs, and the feet.

The patient is **standing**.

Nervous System

The complete examination of the nervous system can also be done at the end of the examination. It consists of the five segments: *mental status*, *cranial nerves* (including funduscopic examination), *motor system*, *sensory system*, and *reflexes*.

The patient is **sitting or supine**.

Mental Status.

If indicated and not done during the interview, assess the patient's orientation, mood, thought process, thought content, abnormal perceptions, insight and judgment, memory and attention, information and vocabulary, calculating abilities, abstract thinking, and constructional ability.

Cranial Nerves.

If not already examined, check sense of smell, strength of the temporal and masseter muscles, corneal reflexes, facial movements, gag reflex, and strength of the trapezia and sternocleidomastoid muscles. Perform funduscopic examination if not done yet.

Motor System.

Assess muscle bulk, tone, and strength of major muscle groups. *Cerebellar function*: rapid alternating movements (RAMs), point-to-point movements, such as finger-to-nose (F → N) and heel-to-shin (H → S), gait.

Sensory System.

Assess pain, temperature, light touch, vibration, and discrimination. Compare right with left sides and distal with proximal areas on the limbs.

Reflexes.

Including biceps, triceps, brachioradialis, patellar, Achilles deep tendon reflexes; also plantar reflexes or Babinski response (see p. 133).

Additional Examinations

The *rectal* and *genital* examinations are often performed at the end of the physical examination. Patient positioning is as indicated.

Genital and Rectal Examination in Men.

Inspect the sacrococcygeal and perianal areas. Palpate the anal canal, rectum, and prostate. Examine the penis and scrotal contents and check for indirect hernias. If the patient cannot stand, examine the genitalia before doing the rectal examination.

The patient is **lying on his left side** (lateral recumbent or Sims position, p. 119) for the rectal examination (or standing and bending forward).

Genital and Rectal Examinations in Women.

Examine the external genitalia, vagina, and cervix, with a chaperone when needed. Obtain a Pap smear. Palpate the uterus and adnexa bimanually. Perform the rectal examination if indicated.

The patient is **supine in the lithotomy position** (p. 119). You should be seated during examination with the speculum, then standing during bimanual examination of the uterus, adnexa (and rectum as indicated).

ADAPTING THE PHYSICAL EXAMINATION: SPECIFIC PATIENT CONDITIONS

As you progress through your training, you may need to modify your physical examination due to the patient's clinical status, which in turn may dictate changes in your sequence of examination. These situations include patients who are:

- Bedbound
- Wheelchair bound
- Postprocedure
- Obese
- In pain
- On special precautions

For the approach and modification of clinical skills for specific patient populations, see [Chapter 25](#), Children: Infancy through Adolescence, pp. 945–992; [Chapter 26](#), Pregnant Woman, pp. 1087–1091; and [Chapter 27](#), Older Adult, pp. 1132–1138.

Patient on Bedrest

Patients on bedrest are often required to abstain from weightbearing or certain activities as a precaution after an injury or surgical procedure. Often, this only allows examination of the anterior head, neck, and chest with the patient lying supine. If it is safe for the patient to roll over on the bed, you will be able to perform an examination of the posterior region such as auscultation of the posterior chest. Since patients on bedrest are at risk of developing pressure injuries, rolling the patient to one side also allows you to examine the entire skin in the back, especially the area that is in constant contact with the bed surface such as the sacral area.

See [Evaluating the Bedbound Patient in Chapter 10, Skin, Hair, and Nails](#), p. 298.

Patient Using a Wheelchair

In a 2013 study, 76% of clinicians reported examining patients in their wheelchairs, and 44% admitted parts of the examination were omitted or

skipped when a perceived barrier was encountered.¹⁷ Certain examination maneuvers like the head and neck, cardiovascular, and pulmonary exams can be easily performed with the patient sitting in the wheelchair and leaning forward if necessary. However, some maneuvers, like the abdominal exam, must be done in the supine position, so the patient must transfer from the wheelchair to the examination table or bed. Have the patient position the wheelchair parallel and up against the table or bed. Then, if possible, have the patient stand up and pivot toward the bed. Provide assistance if needed. Since these patients often spend considerable amounts of time sitting in their wheelchairs, pursue detailed skin examination to look for pressure injuries. The major areas to look for these injuries are pressure points in the sacrum, heels, calves, elbows, and spine.

Patient Who Is Postprocedure

Examining patients after a surgical procedure can be puzzling for novice examiners. Often, the patient may still be recovering from the effects of anesthesia, thus making following commands difficult. Patients may also be on certain restrictions, limiting your performance of certain examination maneuvers. Before examining a patient postprocedure, confirm any restrictions of movement from the supervising clinician. These restrictions are most common after spinal and orthopedic surgeries and procedures performed using vascular access in which the patient must be in the supine position for up to 4 hours after the procedure. Pay particular attention to the surgical site and its dressing; the abdomen for return of bowel function; and, depending on the operation, peripheral vascular or neurologic examinations. These exams, though brief, are routinely done to monitor the patient's recovery. Inspect the current dressing to ensure that it is clean and dry. You should also inspect the wound under the dressing, if possible, to check for good wound healing via primary or secondary intention. Also inspect for signs of continued bleeding from the surgery or infection like erythema, warmth, wound discharge, or excessive drainage. Also assess drains, lines, and tubes such as chest tubes, indwelling catheters, and large intravenous lines.

Patient Who Is Obese

Obesity is a common disorder that threatens patients with significant morbidity and mortality.^{18,19} Patients who are obese provide unique challenges during a physical examination due to adipose tissue obscuring certain areas of examination and palpation of underlying structures. When examining patients, note the patient's fat distribution. If it is centered around the abdomen rather than the pelvis, the patient is at higher risk for metabolic syndrome disorders such as cardiovascular disease and diabetes mellitus. When examining the skin, you should examine within body folds. Since these areas are usually moist, warm, and often missed in daily hygiene, they are prone to skin breakdown and infection. Also inspect the lower extremities for any signs of skin breakdown, swelling, or vascular changes, which are all chronic signs of obesity. In addition, disorders like breast cancer (from increased adipose tissue conversion into estrogen), heart failure, and hypoventilation are associated with obesity, so complete breast (including men), cardiovascular, and pulmonary examinations are crucial.^{18,19}

Patient in Pain

Patients in pain present a challenge to the beginning student because you must balance the need to assess important physical findings with the possibility that the maneuvers themselves can exacerbate the patient's pain. Therefore, the first step in examining a patient in pain is observation. Look for signs of distress like an increased respiratory rate, sweating, tearing, and facial expressions such as grimacing or biting. In addition, assess the patient's vital signs, as pain commonly elevates blood pressure and heart rate.^{20–22} If the patient is in pain prior to examination, or a critical examination is expected to exacerbate the pain, consider controlling the pain before starting the examination. If your patient cannot perform a certain maneuver, use other characteristics of the pain to help determine possible causes. Patients who are nonverbal or in a coma can still experience pain, especially if they are postprocedure, bedbound, or in the intensive care setting. Note their vital signs, facial expressions, signs of agitation, and withdrawal to guide your pain assessment and subsequent management.^{20–22}

Patient on Special Precautions

You must wear special personal protective equipment (PPE) when examining a patient who has an infection or at risk for developing an infection. Using

protective equipment may present a barrier for certain parts of the examination. For example, if the infectious precautions require a self-contained head cover, you will be prevented from doing auscultation using a stethoscope. You may be unable to palpate the patient's skin if you are required to wear gloves. Omit this part of the examination and document accordingly.

See discussion of Transmission-Based Precautions on p. 122.

RECORDING YOUR FINDINGS

Recall that your goal is to produce a clear, concise, but comprehensive report that documents key findings and communicates your assessment in a succinct format to clinicians, consultants, and other members of the health care team (review [Box 1-20](#). Checklist to Ensure a Quality Clinical Record, pp. 31–32). Study [Box 4-9](#) and scrutinize the documentation of the physical examination findings. Note the standard format of the clinical record from *General Survey* to *Neurological Examination*. Additional sample documentation can also be found in each of the regional chapters.

See the documentation of Patient MN's health history in the Recording Your Findings section of [Chapter 3](#), Health History, pp. 103–106 and the summary statement, assessment, and plan in the Recording Your Findings section of [Chapter 5](#), Clinical Reasoning, Assessment, and Plan, p. 152.

Box 4-9. The Case of Patient MN—Physical Examination

Physical Examination

General Survey: MN is a short, overweight, middle-aged female, who is animated and responds quickly to questions. Her hair is well groomed. Her color is good, and she lies flat without discomfort.

Vital signs: Ht (without shoes) 157 cm (5'2"). Wt (dressed) 65 kg (143 lb). BMI 26. BP 164/98 right arm, supine; 160/96 left arm, supine; 152/88 right arm, supine with wide cuff. Heart rate (HR) 88 and regular. Respiratory rate (RR) 18. Temperature (oral) 98.6 °F.

Skin: Palms cold and moist, but color good. Scattered cherry angiomas over upper trunk. Nails without clubbing, cyanosis.

Head, Eyes, Ears, Nose, Throat (HEENT): **Head:** Hair of average texture. Scalp without lesions, normocephalic/atramatic (NC/AT). **Eyes:** Vision 20/30 in each eye. Visual fields

full by confrontation. Conjunctiva pink; sclera white. Pupils 4 mm constricting to 2 mm, round, regular, equally reactive to light. Extraocular movements intact. Disc margins sharp, without hemorrhages, exudates. No arteriolar narrowing or A-V nicking. **Ears:** Cerumen partially obscures right tympanic membrane (TM); left canal clear, TM with good cone of light. Acuity good to whispered voice. Weber midline. AC > BC. **Nose:** Mucosa pink, septum midline. No sinus tenderness. **Mouth:** Oral mucosa pink. Dentition good. Tongue midline. Tonsils absent. Pharynx without exudates.

Neck: Neck supple. Trachea midline. Thyroid isthmus barely palpable, lobes not felt.

Lymph nodes: No cervical, axillary or epitrochlear nodes.

Thorax and lungs: Thorax symmetric with good excursion. Lungs resonant on percussion. Breath sounds vesicular with no added sounds. Diaphragms descend 4 cm bilaterally.

Cardiovascular: Jugular venous pressure 1 cm above the sternal angle, with head of examining table raised to 30 degrees. Carotid upstrokes brisk, without bruits. Apical impulse discrete and tapping, barely palpable in the 5th left interspace, 8 cm lateral to the midsternal line. Good S₁, S₂; no S₃ or S₄. A II/VI medium-pitched midsystolic murmur at the 2nd right interspace; does not radiate to the neck. No diastolic murmurs.

Breasts: Pendulous, symmetric. No masses; nipples without discharge.

Abdomen: Protuberant. Well-healed scar, right lower quadrant. Bowel sounds active. No tenderness or masses. Liver span 7 cm in right midclavicular line; edge smooth, palpable 1 cm below right costal margin (RCM). Spleen not felt. No costovertebral angle tenderness (CVAT).

Genitalia: External genitalia without lesions. Mild cystocele at introitus on straining. Vaginal mucosa pink. Cervix pink, parous, and without discharge. Uterus anterior, midline, smooth, not enlarged. Adnexa not palpated due to obesity and poor relaxation. No cervical or adnexal tenderness. Pap smear taken. Rectovaginal wall intact.

Rectal: No external hemorrhoids, with tight sphincter tone, rectal vault without masses. Stool brown, negative for occult blood.

Extremities: Warm and without edema. Calves supple, nontender.

Peripheral vascular: Trace edema at both ankles. No varicosities in lower extremities. No stasis pigmentation or ulcers. Pulses (2+ = brisk, or normal):

	Radial	Femoral	Popliteal	Dorsalis Pedis	Posterior Tibial
RT	2+	2+	2+	2+	2+
LT	2+	2+	2+	2+	2+

Musculoskeletal: No joint deformities or swelling on inspection and palpation. Good range of motion in hands, wrists, elbows, shoulders, spine, hips, knees, ankles.

Neurologic: **Mental Status:** Alert and cooperative. Thought processes are coherent and insight is good. Oriented to person, place, and time. **Cranial nerves:** II to XII intact. **Motor:** Good muscle bulk and tone. **Strength:** 5/5 bilaterally in deltoids, biceps, triceps, hand grips, iliopsoas, hamstrings, quadriceps, tibialis anterior, and gastrocnemius. **Cerebellar:** Rapid alternating movement (RAMs) and point-to-point movements intact. Gait stable, fluid. **Sensory:** Pinprick, light touch, position sense, vibration, and stereognosis intact. Romberg negative. **Reflexes:**



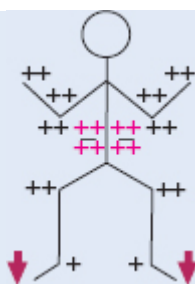

REFERENCES

1. Zoneraich S, Spodick David H. Bedside science reduces laboratory art. Appropriate use of physical findings to reduce reliance on sophisticated and expensive methods. *Circulation*. 1995;91(7):2089–2092.
2. Elhassan M. Physical examination checklist for medical students: can less be more? *Int J Med Educ*. 2017;8:227–228.
3. Patel N, Ngo E, Paterick TE, et al. Should doctors still examine patients? *Int J Cardiol*. 2016;221:55–57.
4. Elder A, Chi J, Ozdalga E, et al. A piece of my mind. The road back to the bedside. *JAMA*. 2013;310(8):799–800.
5. Herrle SR, Corbett EC Jr, Fagan MJ, et al. Bayes' theorem and the physical examination: probability assessment and diagnostic decision making. *Acad Med*. 2011;86:618–627.
6. McGee S. Evidence-based Physical Diagnosis. 2012.
7. Mookherjee S, Pheatt L, Ranji SR, et al. Physical examination education in graduate medical education—a systematic review of the literature. *J Gen Intern Med*. 2013;28(8):1090–1099.
8. Smith MA, Burton WB, Mackay M. Development, impact, and measurement of enhanced physical diagnosis skills. *Adv Health Sci Educ Theory Pract*. 2009;14(4):547–556.
9. Verghese A, Horwitz RI. In praise of the physical examination. *BMJ*. 2009;339:b5448.
10. (CDC) CfDcAP. Guidelines for isolation precautions: preventing transmission of infectious agents in healthcare settings. <https://www.cdc.gov/infectioncontrol/guidelines/isolation/index.html>. Published 2007. Accessed 13 November 2018.
11. Prevention CfDcA. Guide to infection prevention in outpatient settings. Minimum expectations for safe care. <http://www.cdc.gov/HAI/settings/outpatient/outpatient-care-guidelines.html>. Published 2011. Accessed 13 November 2018.
12. Prevention CfDcA. Hand Hygiene in Healthcare Settings. Available at <http://www.cdc.gov/handhygiene/>. Published 2015. Updated 3 May 2018. Accessed 13 November 2018.
13. Prevention CfDcA. Precautions to prevent the spread of MRSA in healthcare settings. Available at <http://www.cdc.gov/mrsa/healthcare/clinicians/precautions.html>. Published 2007. Updated 24 March 2016. Accessed 13 November 2018.

14. Prevention CfDCA. Bloodborne infectious diseases: HIV/AIDS, Hepatitis B, Hepatitis C. Available at <http://www.cdc.gov/niosh/topics/bbp/universal.html>. Published 2007. Updated 6 September 2016. Accessed 13 November 2018.
15. Bearman G, Bryant K, Leekha S, et al. Healthcare personnel attire in non-operating-room settings. *Infect Control Hosp Epidemiol*. 2014;35(2):107–121.
16. Treacle AM, Thom KA, Furuno JP, et al. Bacterial contamination of health care workers' white coats. *Am J Infect Control*. 2009;37(2):101–105.
17. Pharr JR. Accommodations for patients with disabilities in primary care: a mixed methods study of practice administrators. *Glob J Health Sci*. 2013;6(1):23–32.
18. Greenway F. Clinical evaluation of the obese patient. *Prim Care*. 2003;30(2):341–356.
19. Blackburn GL, Kanders BS. Medical evaluation and treatment of the obese patient with cardiovascular disease. *Am J Cardiol*. 1987;60(12):55G–58G.
20. Hamill-Ruth RJ, Marohn ML. Evaluation of pain in the critically ill patient. *Crit Care Clin*. 1999;15(1):35–54, v–vi.
21. Manfredi PL, Breuer B, Meier DE, et al. Pain assessment in elderly patients with severe dementia. *J Pain Symptom Manage*. 2003;25(1):48–52.
22. Gelinas C, Fillion L, Puntillo KA. Item selection and content validity of the critical-care pain observation tool for non-verbal adults. *J Adv Nurs*. 2009;65(1):203–216.

CHAPTER 5

Clinical Reasoning, Assessment, and Plan

The Bates' suite offers these additional resources to enhance learning and facilitate understanding of this chapter:

- *Bates' Pocket Guide to Physical Examination and History Taking*, 9th edition
- *Bates' Visual Guide to Physical Examination*
- thePoint online resources, for students and instructors:
<http://thepoint.lww.com>

After completing the history and physical examination, you reach the critical step of formulating a *differential diagnosis*. Using sound clinical reasoning, you must analyze your findings and identify a list of potential causes for the patient's problems. The length of the list will reflect your uncertainty about the possible explanation for a given problem. It will start with the most likely explanation but will also include other plausible diagnoses, particularly those that have serious consequences if undiagnosed and untreated. You will assign probabilities to the various diagnoses that correspond to how likely you consider them to be as explanations for your patient's problem.

The process of clinical reasoning may seem opaque and even mysterious to beginning students. Experienced clinicians often think quickly, with little overt or conscious effort. They differ widely in personal style, communication skills, clinical training, experience, and expertise. Some clinicians may find it difficult to explain the logic behind their clinical thinking. As an active learner, you will be expected to ask teachers and clinicians to elaborate on the fine points of their clinical reasoning and decision making.^{1,2} As you gain experience, your clinical reasoning will begin at the outset of the patient encounter, not at the end. Think about these steps as you see your first patients. As with all patients, focus on determining

“What explains this patient’s concerns?” and “What are the findings, problems, and diagnoses?” ^{3,4}

Chapter Content Guide

- Clinical Reasoning: Process
 - Basic Structure of the Clinical Reasoning Process
 - Clinical Diagnostic Errors
- Clinical Reasoning: Documentation
 - Document the Problem Representation (Summary Statement)
 - Assessment and Plan
- Recording Your Findings
- Progress Note and Patient Problem List in the Electronic Health Record
- Oral Presentation

CLINICAL REASONING: PROCESS

Kahneman describes two different thought processes when making decisions, a theory known as “*dual processing*.”⁵ *System 1* or the *intuitive system* is fast and an automatic reaction to information that functions on mental shortcuts called *heuristics*, which are formulaic response patterns based on formed habits. These are difficult to change or manipulate. *System 2* or the *hypothetico-deductive system* is a more tempered, controlled thought process. It is subject to conscious judgments and attitudes and uses logic and probabilities to come to a conclusion. This process is time and resource intensive and requires more cognitive effort.⁶ Cognitive psychologists have shown that clinicians use a number of methods for clinical problem solving that involve both *System 1* and *System 2* thinking.^{7–14} These methods are not mutually exclusive, and clinicians rely on different blends of clinical reasoning approaches in different scenarios (Fig. 5-1).

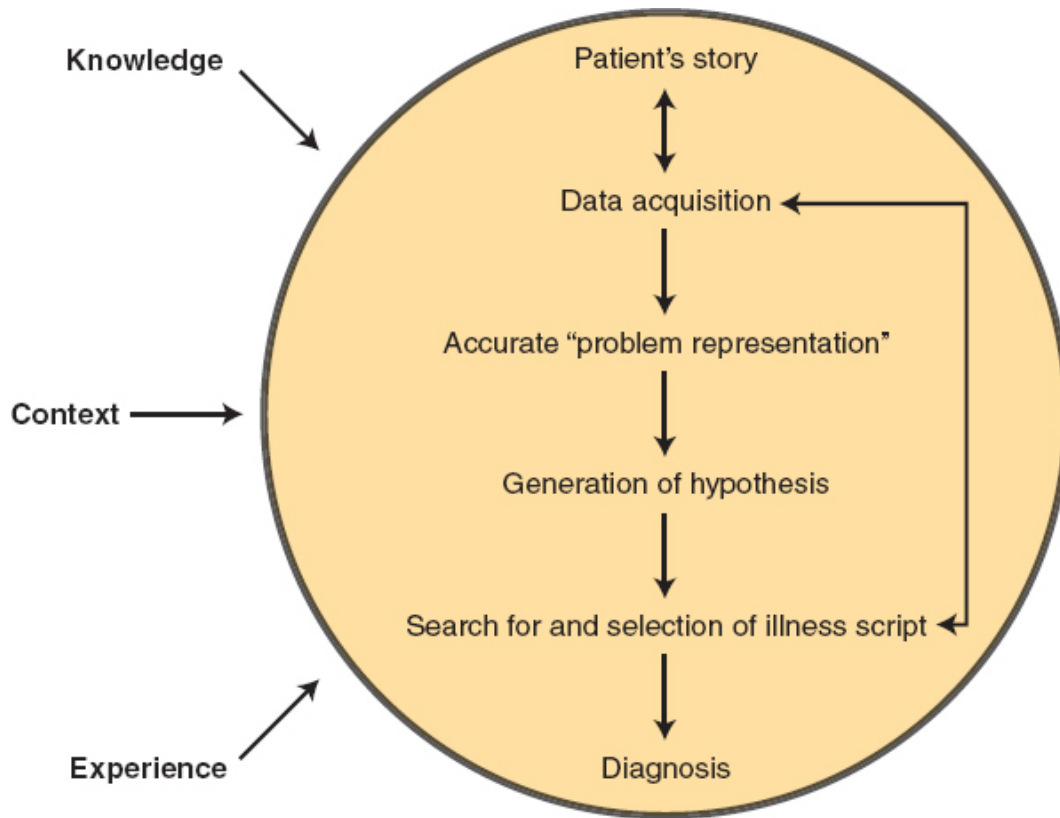

FIGURE 5-1. Key elements of the clinical diagnostic reasoning process. (From Bowen JL. *N Engl J Med*. 2006;355(21):2217–2225. Copyright © 2006 Massachusetts Medical Society. Reprinted with permission from Massachusetts Medical Society.)

Basic Structure of the Clinical Reasoning Process

The basic process of clinical reasoning ([Box 5-1](#)) starts with the information you have gathered from your patient.^{10,15} This data includes historical information, findings from your physical examination, and any preliminary diagnostic and laboratory testing. These may also include information you have obtained from other clinicians and from your review of the patient’s prior health records. These have been discussed extensively in previous chapters. The next step is to organize and interpret these sets of information with the goal of creating a concise and appropriate *problem representation* (documented in the clinical record as the *summary statement*). Make it a point to ask your supervising clinicians to articulate (“think out loud”) this critical step in the clinical reasoning process. Often, experienced clinicians may not be consciously aware of this cognitive step.¹⁰ From this problem representation, generate, prioritize, and test a list of possible diagnosis until you have selected a *working diagnosis*—one that fits your patient’s problem

best. Your working diagnosis will then be your basis for selecting your patient's treatment plan.

See details of information gathering in [Chapter 3, Health History](#), pp. 81–88 and [Chapter 4, Physical Examination](#), pp. 126–129.

Box 5-1. Basic Structure of the Clinical Reasoning Process^{10,15}

- Gathering initial patient information (health history and physical examination)
- Organizing and interpreting information to synthesize the problem (problem representation)
- Generating hypotheses (*differential diagnosis*) for patient's problem
- Testing hypotheses until a working diagnosis is selected
- Planning the diagnostic and treatment strategy

Gathering Initial Patient Information (Health History and Physical Examination).

The process of gathering information from the health interview and physical examination has been extensively discussed in [Chapter 3, Health History](#) and [Chapter 4, Physical Examination](#). Additional information may also be available to you before and after the clinical encounter, such as prior health records and comments from family members, caregivers, health care providers, or any person with knowledge of the patient. This includes the patient's *symptoms* elicited during the history, the *signs* you observed during the physical examination, and any laboratory and other reports available to you. Be methodical and organized to make sure that all abnormal and unexpected findings are identified. As you progress in your clinical reasoning skills, this process will increasingly occur during the patient encounter, in real time. However, it is always good practice to revisit your data at the conclusion of the encounter to ensure no abnormal findings were missed. Once you have a list of abnormal findings, you can begin to organize them in a way that helps narrow the list of possible causes of these findings.

Organizing and Interpreting Clinical Information.

It is often challenging to decide whether clinical data fit into one problem or several problems. If there is a relatively long list of symptoms and signs, and an equally long list of potential explanations, one approach is to *tease out*

separate clusters of observations and analyze one cluster at a time. Several identifying differentiating and key clinical features may help.¹⁰ Experienced clinicians often organize findings from gathered patient information almost immediately and automatically. However, as a novice, you may start by utilizing one or several of the following approaches.

Anatomic Location. You can organize your information by clustering your findings *anatomically*, which could point to a potential source of the problem. The symptom of a scratchy throat and the sign of an erythematous inflamed posterior pharynx, for example, clearly localize the problem to the pharynx. A complaint of headache leads you quickly to the structures of the skull and brain. Other symptoms, however, may present greater difficulty. Chest pain, for example, can originate in the coronary arteries, the stomach and esophagus, or the muscles and bones of the thorax. If the pain is exertional and relieved by rest, either the heart or the musculoskeletal components of the chest wall may be involved. If the patient notes pain only when carrying groceries with the left arm, the musculoskeletal system becomes the likely culprit. When localizing findings, be as specific as your data allow; however, you may have to settle for a body region, such as the chest, or a body system, such as the musculoskeletal system. On the other hand, you may be able to define the exact structure involved, such as the left pectoral muscle. Some symptoms and signs are constitutional and cannot be localized, such as fatigue or fever. Furthermore, some groups of signs and symptoms, such as those caused by endocrine disorders or exposures to toxins, may not be anatomically related despite their common cause.

Age. The patient's *age* may help; younger and otherwise healthy patients are more likely to have a single disease, whereas older patients tend to have multiple diseases.

Timing of Symptoms. The *timing* of symptoms is often useful. For example, an episode of pharyngitis 6 weeks ago is probably unrelated to the fever, chills, pleuritic chest pain, and cough that prompted an office visit today. To use timing effectively, you need to know the natural history of various diseases and conditions. A yellow penile discharge followed 3 weeks later by a painless penile ulcer suggests two problems: gonorrhea and primary syphilis. In contrast, a penile ulcer followed in 6 weeks by a

maculopapular skin rash and generalized lymphadenopathy suggests two stages of the same problem: primary and secondary syphilis.

Involvement of Different Body Systems. Involvement of the *different body systems* may help group clinical data. If symptoms and signs occur in a single system, one disease may explain them. Problems in different, apparently unrelated, systems often require more than one explanation. Again, knowledge of disease patterns is necessary. For example, you might decide to group a patient's high blood pressure and sustained apical impulse together with flame-shaped retinal hemorrhages, place them in the cardiovascular system, and label the constellation "hypertensive cardiovascular disease with hypertensive retinopathy." You would develop another explanation for the patient's mild fever, left lower quadrant tenderness, and diarrhea.

Multisystem Conditions. With experience, you will become increasingly adept at recognizing *multisystem conditions* and building plausible explanations that link manifestations that are seemingly unrelated. To explain cough, hemoptysis, and weight loss in a 60-year-old plumber who has smoked cigarettes for 40 years, you would rank lung cancer high in your differential diagnosis. You might support your diagnosis with your observation of the patient's cyanotic nailbeds. With experience and continued reading, you will recognize that his other symptoms and signs fall under the same diagnosis. Dysphagia would reflect extension of the cancer to the esophagus, pupillary asymmetry would suggest pressure on the cervical sympathetic chain, and jaundice could result from metastases to the liver. In another example of multisystem disease, a young man who presents with odynophagia, fever, weight loss, purplish skin lesions, leukoplakia, generalized lymphadenopathy, and chronic diarrhea is likely to have acquired immune deficiency syndrome (AIDS). Related risk factors should be explored promptly.

Synthesizing Clinical Information and Developing the Problem Representation.

As clinical information is gathered and organized during a patient encounter, the clinician simultaneously *synthesizes* this information to form a *problem representation*—a clinician's evolving sense of the clinical picture. It

usually contains the *patient's initial information* (chief complaint, epidemiology, and risk factors), *key features in the history and physical examination*, and *results of diagnostic testing*. In your clinical documentation, the problem representation is called the *Summary Statement*. The problem representation becomes more and more detailed as additional data is collected as exemplified in the unfolding clinical case in [Box 5-2](#).¹⁶

See how to document the problem representation as the Summary Statement, pp. 146–147.

Box 5-2. Case Example: Development of a Problem Representation

Part 1: A 57-year-old male comes to the emergency room with a chief complaint of pain in his chest for the past 2 hours.

The first step in synthesizing this information and formulating your problem representation is to identify the *salient* patient information. Your initial problem representation may be: “A 57-year-old male with acute onset of chest pain.”

Part 2: He says that he was shoveling snow from his driveway when he suddenly developed a moderately severe pain in the center of his chest right behind the sternum. The pain lasted for approximately 1–2 minutes and did not move anywhere else. He said that the pain was accompanied by shortness of breath. He has smoked one pack of cigarettes per day for the last 35 years and has a history of congestive heart failure.

As you gather more information from the patient and synthesize the information further, adding now the additional salient history and clinical findings in the physical examination may yield the following problem representation: “A 57-year-old male with congestive heart failure and a 35 pack-year smoking history presenting with acute, severe, exertional, retrosternal pain and associated shortness of breath.”

Part 3: His physical examination is notable for cardiovascular findings of an S₃ gallop that is new, chest findings showing crackles in both lung bases, and swelling of both of his legs.

Your resulting problem representation for the case could be: “A 57-year-old man with congestive heart failure and a 35 pack-year smoking history presenting with acute, severe, exertional, retrosternal pain and associated shortness of breath. His examination is notable for a new S₃ gallop, bibasilar crackles, and bilateral lower extremity edema.”

This is an important step in the clinical reasoning process. The development of a well-developed and concise problem representation guides a clinician to generating a hypothesis and developing the differential diagnosis. This

summary rarely contains unnecessary data and rarely leaves out any significant data. An accurate problem representation also helps activate appropriate illness scripts (see [Box 5-5](#), p. 142).

Generating Hypotheses by Searching for the Probable Cause of the Findings.

For early learners, or for clinicians encountering a new or challenging set of clinical problems, an organized, stepwise approach is critical to avoid cognitive errors ([Box 5-3](#)). For each identified problem or cluster of problems you will generate a clinical hypothesis. Draw on the full range of your knowledge and experience and read widely. It is at this point that reading about diseases and abnormalities is most useful. By consulting the clinical literature, you embark on the lifelong goal of *evidence-based decision making and clinical practice*.^{17–21} At first, your hypotheses may not be highly specific, but proceed as far as your knowledge and available data allow.

Box 5-3. Approaches to Searching for Probable Causes of the Findings

- Generate an exhaustive list
- Match findings against all conditions that can produce them
- Eliminate diagnostic possibilities that fail to explain the findings
- Weigh competing possibilities and select the most likely diagnosis
- Give special attention to potentially life-threatening conditions

Generate an Exhaustive List. As a novice clinician, this is what you are most likely to be familiar with. This approach is based on understanding the underlying mechanisms of the disease process in question. This is where every possible question is asked, and every piece of available information is collected and organized to help arrive at the diagnosis. You can list pathologic processes involving diseases of a body system or structure or pathophysiologic processes reflecting derangements of biologic functions, such as heart failure or migraine headache. Still other problems are psychopathologic, such as disorders of mood like depression or headache as an expression of a somatic symptom disorder. [Box 5-4](#) describes helpful diagnostic development tools for this method.^{16,22} Although this degree of

completeness is helpful for a student such as yourself early in your training, once you are more experienced, you may not have the luxury of time or the energy to employ this method for every patient.

Box 5-4. Memory Aids for Generating Differential Diagnosis (Exhaustive Method)

Tom G. Prince, MD, Psychiatrist, General Hospital

Toxin/Trauma including medications

Oncologic

Musculoskeletal/Rheumatologic

Gastrointestinal

Pulmonary

Renal

Infectious

Neurologic

Cardiovascular

Endocrine

Metabolic/Genetic

Dermatologic

Psychiatric

Genitourinary/Gynecologic

Hematologic

*VINDICATE*²²

Vascular

Infectious

Neoplastic

Drug related

Inflammatory/Idiopathic/Iatrogenic

Congenital

Autoimmune/Allergic

Trauma/Toxic

Endocrine/Metabolic

Select the Most Specific and Critical Findings to Support Your Hypothesis. Look for clues that can help generate a differential diagnosis and distinguish between diseases with shared characteristics. These could be descriptors that are characteristic of the diagnoses (*defining features*) or features unique to disease (*discriminating feature*) and therefore useful for distinguishing the diagnoses from one another (Fig. 5-2).¹⁰

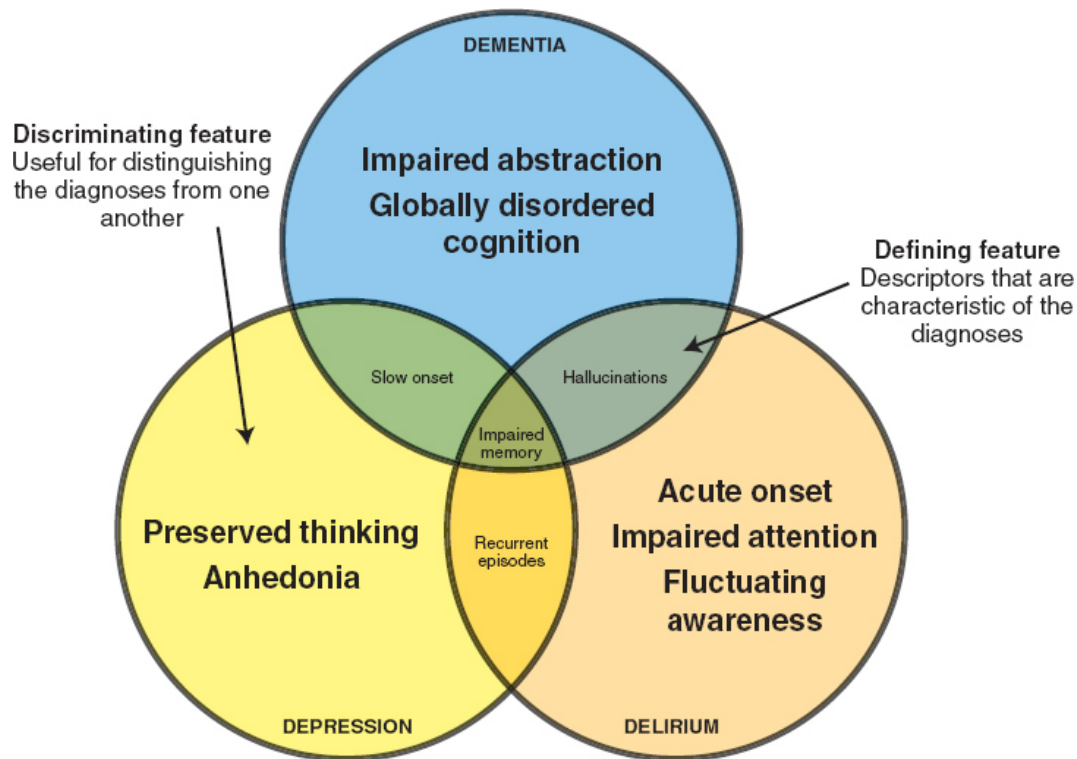

FIGURE 5-2. Defining and discriminating features: memory impairment.

For example, if the patient reports “*the worst headache of her life*,” nausea, and vomiting, and you find altered mental status, papilledema, and meningismus, build your hypothesis around elevated intracranial pressure rather than gastrointestinal disorders.

Match Findings Against All Causative Conditions (Illness Scripts). In this method, a pattern of clues or clinical characteristics (*illness script*) trigger a memory response to a clinician’s previously learned information (Box 5-5). The clinician tries to see if the patient’s problem can match one of these patterns during the clinical encounter. Typically, as a novice learner, your illness scripts will consist of prototypical or “textbook” characteristic presentations of diseases. You will then refine this over time with increasing clinical experience and further learning from experienced clinicians and experts.

Box 5-5. Example: Illness Script for Acute Coronary Syndrome

Acute Coronary Syndrome

Epidemiology/Pathophysiology	Older age, risk factors include diabetes, hypertension, dyslipidemia, family history, tobacco use
Time course	Acute onset, not necessarily preceded by exertional angina
Clinical presentation	Chest pain, with crescendo to maximal pain; often dull and substernal, radiating to arms/shoulders; diaphoresis; dyspnea; nausea/vomiting, diaphoresis; tachycardia on examination
Diagnostic studies	Elevated cardiac biomarkers; ST elevation/depression, T-wave changes on ECG; regional wall motion abnormality on echocardiogram

An everyday example can be used to illustrate this process. If someone asks you to visualize a typical fire truck in your mind, you will likely be imagining a large, red truck, with lights, a ladder, and a hose. This is a typical, textbook “script” for fire trucks based on books, media, and real-life experiences. Even most children would be able to describe this and recognize a fire truck on the street. However, most adults, with more real-world experience, would also recognize a large yellow truck with a hook and a ladder as a fire truck—a less common presentation of a very common vehicle.

Even early in your clinical training, you have already developed illness scripts for common conditions. Consider a patient with acute appendicitis—picture this patient in your mind, in an emergency room. How old is the patient? What symptoms is the patient complaining? When did these symptoms start? How does the patient appear, and what key physical examination findings would you expect? Most people will imagine a young patient, with abdominal pain, and perhaps with nausea and vomiting. The abdominal pain probably started a day or two ago as opposed to last month. The patient would probably be uncomfortable and have a tender abdomen on physical examination.

Knowledge recalled as illness scripts has a predictable structure: the predisposing conditions, the pathophysiologic insult, and the clinical consequences.¹⁰ In concrete terms, the elements of an illness script often include a disease’s pathophysiology, epidemiology, time course, salient symptoms and signs, diagnostics, and treatment.²³ Box 5-5 provides an example of a basic illness script that represents the most common historical information of a patient presenting with acute coronary syndrome.

As you progress through your training and gain clinical experience your illness scripts will increase in number, detail, and nuance.¹⁴ Not only will you get better at recognizing common diseases more quickly, but you will be able to appreciate the subtle nuances of a disease's characteristics including an awareness of less common ways that disease can manifest in a given patient.

Eliminate Diagnostic Possibilities That Fail to Explain the Findings. For example, you might consider cluster headache as a cause of Patient MN's headaches (see [Box 5-10](#), pp. 149–150), but eliminate this hypothesis because it fails to explain the patient's throbbing bifrontal localization with associated nausea and vomiting. Also, the pain pattern is atypical for cluster headache—it is not unilateral, boring, or occurring repetitively at the same time over a period of days, nor is it associated with lacrimation or rhinorrhea.

Weigh Competing Possibilities and Select the Most Likely Diagnosis. Look for a close match between the patient's clinical presentation and a typical case of a given condition. Other clues help in this selection. The statistical probability of a given disease in a patient of this age, sex, ethnic group, habits, lifestyle, and locality should greatly influence your selection.

For example, you should consider the possibilities of osteoarthritis and metastatic prostate cancer in a 70-year-old male with back pain, but not in a 25-year-old female with the same complaint. The *timing* of the patient's illness also makes a difference. Headache in the setting of fever, rash, and stiff neck that develops suddenly over 24 hours suggests quite a different problem than recurrent headache over a period of years associated with stress, visual scotoma, and nausea and vomiting relieved by rest.

Giving Special Attention to Potentially Life-Threatening Conditions.

One rule of thumb is to always include “the worst-case scenario” in your differential diagnosis and make sure you have ruled out this possibility based on your findings and patient assessment. Your goal is to minimize the risk of missing unusual or infrequent conditions such as meningococcal meningitis,

bacterial endocarditis, pulmonary embolus, or subdural hematoma that are particularly ominous.

Testing Hypotheses and Establishing a Working Diagnosis.

Now that you have made a hypothesis about the patient's problem, you are ready to *test your hypothesis*. You are likely to need further history, additional maneuvers on physical examination, or laboratory studies or x-rays to confirm or rule out your tentative diagnosis or to clarify which of two or three possible diagnoses are most likely. When the diagnosis seems clear-cut—a simple upper respiratory infection or a case of hives, for example—these steps may not be necessary.

Establish a working definition of the problem at the highest level of explicitness and certainty that the data allow. You may be limited to a symptom, such as “tension headache, cause unknown.” At other times, you can define a problem more specifically based on its anatomy, disease process, or cause. Examples include “bacterial meningitis, pneumococcal,” “subarachnoid hemorrhage, left temporoparietal lobe,” or “hypertensive cardiovascular disease with left ventricular dilatation and heart failure.” Although most diagnoses are based on the identification of abnormal structures, disease processes, and clinical syndromes, patients frequently have clinically unexplained symptoms. You may not be able to move beyond simple descriptive categories such as “fatigue” or “anorexia.” Other problems relate to stressful events in the patient's life such as losing a job or a family member that increase the risk for subsequent illness. Identifying these events and helping the patient develop coping strategies are just as important as managing a headache or a duodenal ulcer.

Planning the Diagnostic and Treatment Strategy.

Planning the diagnostic and treatment strategy flows logically from the working diagnosis you have identified. These steps are often wide ranging and incorporate the diagnostic and therapeutic interventions that you recommend, patient education, changes in medications, needed tests, referrals to other clinicians, and return visits for counseling and support. However, a plan does more than just describe the approach to the patient's problem. Developing an effective plan requires good interpersonal skills and sensitivity to the patient's goals, economic means, competing responsibilities, and family structure and dynamics. It is critical to obtain

both the patient’s agreement and their participation in decision making whenever possible. These discussions should use evidence-based medicine, which exists at the intersection of the best available evidence, clinician judgment, and patient values.²⁴ These practices promote optimal therapy, adherence to treatment, and patient satisfaction, especially since there is often no single “right” plan, but a range of variations and options. It is important to discuss your assessment with the patient before finalizing the *Plan* and proceeding with further testing or evaluation, ensuring the patient’s active participation in the plan of care.

See approaches to communicating with patients in various clinical situations in Chapter 2, Interviewing, Communication, and Interpersonal Skills, pp. 60–68.

Clinical Diagnostic Errors

While learning the process of clinical reasoning, it is also important to consider common sources of error in this process.^{16,25–27} Box 5-6 describes common sources of cognitive error in clinical reasoning.^{28,29}

Box 5-6. Common Types of Clinical Cognitive Errors		
Cognitive Error	Description	Vignette
Anchoring bias	Tendency to perceptually lock onto salient features in the patient’s initial presentation too early in the diagnostic process and failure to adjust in light of later information	A clinician “locks onto” a patient’s description of an aura that precedes her headaches as indicative of a migraine and fails to recognize red flags of increased intracranial pressure that should prompt neuroimaging for this patient
Availability heuristic	Assumption that a diagnosis is more likely, or more frequently occurring, if it more readily comes to mind	A clinician who has recently seen several patients with acute appendicitis does not consider ovarian torsion in an adolescent girl presenting with acute right lower quadrant abdominal pain
Confirmation bias	Seeking supportive evidence for a diagnosis at the exclusion of more persuasive information refuting it	A clinician makes a presumptive diagnosis of an upper respiratory infection in a well-appearing patient presenting with cough, rhinorrhea, and fever, and does not consider pneumonia even after finding asymmetric

		chest wall excursion and dullness to chest percussion on examination
Diagnostic momentum	Prioritizing a diagnosis made by prior clinicians, discounting evidence of alternative explanations	A clinician does not consider acute myocardial infarction in a patient who was recently diagnosed with acid reflux in the setting of similar symptoms
Framing effect	Interpretation of information is influenced heavily by the way in which information about the problem are presented (<i>framed</i>)	A patient is presented as having “frequent emergency room visits for asthma exacerbation in the setting of medication noncompliance.” The clinician fails to explore structural forces that drive medication adherence and fails to explore alternative causes of the current exacerbation
Representation error	Failure to take prevalence into account when estimating the probability of a diagnosis	Clinician who often sees older patients places diverticular bleed high on her differential diagnosis when evaluating rectal bleeding in an adolescent patient
Visceral bias	Visceral arousal (negative and positive feelings toward patients) lead to poor diagnostic decisions	Clinician assumes that a patient who is homeless will not be able to manage a complicated treatment plan and prescribes a simpler, less optimal plan, without discussing the options with the patient

Sources: Croskerry P. *Acad Med.* 2003;78(8):775–780; Weinstein A et al. *MedEdPORTAL.* 2017;13:10650.

An awareness of the cognitive processes used to make decisions can reduce the likelihood of poor decisions.²⁹ You should be vigilant for these errors and follow several general rules to improve your decision-making process (Box 5-7).

Box 5-7. Suggested Rules for Good Decision Making^{7,29}

- Slow down.
- Be aware of base rates for your differentials.
- Consider what data is truly relevant.
- Actively seek alternative diagnoses.
- Ask questions to disprove, rather than confirm, your current hypothesis.
- Remember you are often wrong. Consider the immediate implications of this.

CLINICAL REASONING: DOCUMENTATION

While all of your clinical documentation of the health history and physical examination is a reflection of your data gathering skills, the *Summary Statement*, *Assessment*, and *Plan* represent the most robust reflection of your clinical reasoning and data synthesis skills. The *subjective data* of the health history and the *objective data* from the physical examination and testing are primarily descriptive and factual. As you move to *Assessment*, you go beyond description and observation to analysis and interpretation. You select and cluster relevant pieces of information, analyze their significance, and try to explain them logically using principles of biopsychosocial and biomedical science. Your clinical reasoning process is pivotal to how you interpret the patient's history and physical examination, single out problems identified in the *Assessment*, and move from each problem to its action plan. Not only does your record facilitate clinical reasoning, but it also promotes communication and coordination among the professionals who care for your patient and documents the patient's problems and management for medicolegal purposes.

Document the Problem Representation (Summary Statement)

The problem representation is a synthesis and distillation of the salient information which “makes a case” for your working diagnosis. This is written in your patient's health record as the *summary statement* and often starts the *Assessment* section of the clinical record. A summary statement should not simply be a recitation of the facts. The elements of an effective summary statement include a restated patient's chief complaint and its clinical context with the salient historical information, physical examination findings, and study data results. There is a direct correlation between the summary statement and the illness script for the leading item on your differential diagnosis—the goal is for the summary statement to elicit this diagnosis in the mind of the reader by aligning with the illness script.

A summary statement:

- Is the chief complaint placed in *context* of patient's overall health status
- Includes *pertinent* parts of the history, physical examination, and lab data

- Is succinct and short (no more than two to three sentences)
- Demonstrates your clinical reasoning skills
- Should make a case for the diagnosis
- Is a distillation of your understanding of the case

For example: *“A 57-year-old male with congestive heart failure and a 35 pack-year smoking history presenting with acute, severe, exertional, retrosternal pain and associated shortness of breath. His examination is notable for a new S₃ gallop, bibasilar crackles, and bilateral lower extremity edema.”*

A well-developed summary statement often contains important qualifying adjectives called *semantic qualifiers*. Semantic qualifiers are qualitative terms that are binary in nature (opposing descriptors) that can be used to compare and contrast diagnostic considerations ([Box 5-8](#)).

Box 5-8. Examples of Semantic Qualifiers

- Acute, chronic
- At rest, with activity (*exertional*)
- Constant, intermittent
- Diffuse, localized
- Mild, severe
- Old, new
- Sharp, dull
- Unilateral, bilateral
- Young, old

In the previous example, *“A 57-year-old male with congestive heart failure and a 35 pack-year smoking history presenting with acute, exertional, retrosternal pain, and associated shortness of breath. His examination is notable for a new S₃ gallop, bibasilar crackles, and bilateral lower extremity edema,”* you will notice that the problem representation contained several semantic qualifiers including *“acute,” “severe,” “exertional,” “new,” “bibasilar,”* and *“bilateral.”* These semantic qualifiers tend to focus the list of possible hypotheses (differential diagnosis) to those that relate directly to these terms. [Studies have shown that successful clinicians use](#)

semantic qualifiers more frequently, which is associated with strong clinical reasoning.^{30–32}

Assessment and Plan

Following the summary statement, you should make a list of all of the patient's problems addressed during the clinical encounter. This list should include known diagnoses, symptoms, abnormalities, and psychosocial concerns. It is related to the initial list of abnormalities you have made at the start of the clinical reasoning process; however, it reflects how those observations are analyzed and synthesized.

As such, the Problem List:

- Is a synthesis of all abnormal and unexpected findings during an encounter
- Includes known diagnoses and new/undiagnosed symptoms/signs
- Includes significant social factors that impact health such as food or housing insecurity
- Is prioritized, with the patient's chief complaint on top

In a well-constructed record, the *Assessment* and *Plan* section stems from this list of problems addressed in the clinical encounter. Each problem is listed in order of priority and expanded with an explanation of supporting findings and a differential diagnosis, followed by a plan for addressing that problem. In general, an assessment and plan can be *diagnostic*, *therapeutic*, or both (Box 5-9). If one of your problems in your list is a symptom without a known cause (e.g., anorexia or fatigue), your assessment will include a brief description of the potential causes (your *differential diagnosis*), and your plan will describe your diagnostic steps in reaching a diagnosis. Some elements of management or therapy may also be included. For known diagnoses and chronic conditions your assessment will describe the current status of that condition, and your plan will describe your management moving forward. The status may include symptom or disease control, complications, and current management with adherence to treatment or any adverse effects.

Box 5-9. Annotated Example of Diagnostic and Therapeutic Assessment and Plan

Assessment/Plan: A 62-year-old male with diabetes mellitus and hypertension, on a recent long-haul flight presents with an acute exertional chest pain. On examination, the patient is tachycardic but without leg edema.

1. Chest pain

The patient's known cardiovascular risk factors of hypertension and diabetes mellitus, and the acute onset and exertional nature of the chest pain make this diagnosis most likely. Pulmonary embolism is less likely as the patient has no evidence of shortness of breath or unilateral leg swelling; however, the patient has tachycardia and recently took a long flight.

Plan:

- Request for an EKG and serial troponin levels to evaluate acute coronary syndrome.
- Request for d-dimer. As this patient has low probability for a pulmonary embolism, a negative d-dimer would likely rule out this diagnosis as the cause of the patient's chest pain.

2. Diabetes mellitus, type 2

The diabetes is currently poorly controlled, with a hemoglobin A₁C of 9.0%, on metformin 1,000 mg twice a day. He reports excellent adherence to this medication without any side effects.

Plan:

- After discussing with the patient, a long-acting insulin will be started, as the addition of a second oral agent is unlikely to bring his hemoglobin A₁C to goal. Educate patient on the use of the insulin pen and possible complications. Excellent teach-back.

This is the summary statement.

An example of a *diagnostic assessment*. You should provide supporting evidence for the likelihood of each item in your differential diagnosis.

This is an example of a *diagnostic plan*. You should provide rationale for evaluating each item in your differential diagnosis.

This is an example of a *therapeutic plan*. You should provide rationale for the management of chronic condition or known diagnosis moving forward.

This is an example of a *therapeutic assessment*. You should provide the clinical status of the chronic condition or a known

diagnosis.

Another increasingly prominent item on problem lists is *Health Maintenance*. Routinely listing Health Maintenance helps you track several important health concerns more effectively: immunizations, screening tests such as mammograms or colonoscopies, instructions regarding nutrition or testicular self-examinations, recommendations about exercise or use of seat belts, and responses to important life events. See [Box 5-10](#) for an example of a Health Maintenance section of the Assessment and Plan, pp. 149–150.

Box 5-10. The Case of Patient MN: Summary Statement, Assessment, and Plan

Summary Statement: MN is a 54-year-old female with a history of migraines since childhood presenting with chronic intermittent, progressive pulsatile headaches which are similar in nature to prior attacks and precipitated by current life stressors. The headaches are accompanied by nausea and vomiting. On examination, she has elevated blood pressure but otherwise a normal cardiovascular and nonfocal neurologic examination.

Assessment and Plan:

1. Headaches:

The differential diagnosis includes:

- (a) Migraine headache—this is most likely as the patient has a history of migraine headaches and describes her current headaches as of a similar quality. The pulsatile quality, duration between 4 and 72 hours, associated nausea and vomiting, and disability intensity all support this diagnosis, as does the normal neurologic examination.
- (b) Tension headaches—this is also a possibility as the headaches are bilateral, which is less common in migraine headaches; a 54-year-old female with migraine headaches since childhood, with a throbbing vascular pattern and frequent nausea and vomiting. Headaches are associated with stress and relieved by sleep and cold compresses. There is no papilledema, and there are no motor or sensory deficits on the neurologic examination.
- (c) Other dangerous conditions are less likely. There is no fever, stiff neck, or focal findings to suggest meningitis, and the lifelong recurrent pattern makes subarachnoid hemorrhage unlikely (usually described as “the worst headache of my life”). A normal neurologic and fundoscopic examination make a space-occupying lesion such as tumor less likely as well.

Plan:

- Discuss features of migraine versus tension headaches with the patient. Also discuss warning signs that would prompt urgent reevaluation.
- Discuss biofeedback and stress management.
- Advise patient to avoid caffeine, including coffee, colas, and other carbonated beverages.

- Start nonsteroidal anti-inflammatory drugs (NSAIDs) for headache, as needed.
 - If needed next visit, begin prophylactic medication if headaches are occurring more than 2 days a week or 8 days a month.
2. **Elevated blood pressure:** Elevated systolic and diastolic blood pressure are noted. The patient denies chest pain and shortness of breath and is not symptomatic at the time of the interview, making hypertensive urgency unlikely.
- Plan:
- Discuss standards for assessing blood pressure.
 - Check a hemoglobin A1C to assess for diabetes, which would impact the target blood pressure.
 - Recheck blood pressure in 2 weeks.
 - Discuss weight reduction and exercise programs (see #4).
 - Reduce salt intake.
3. **Cystocele with occasional stress incontinence:** Cystocele on pelvic examination, probably related to bladder relaxation. Patient is perimenopausal. Incontinence reported with coughing, suggesting alteration in bladder neck anatomy. No dysuria, fever, flank pain. Not taking any contributing medications. Usually involves small amounts of urine, no dribbling, so doubt urge or overflow incontinence.
- Plan:
- Explain cause of stress incontinence.
 - Review urinalysis.
 - Recommend Kegel exercises.
 - Consider topical estrogen cream to vagina during next visit if no improvement.
4. **Overweight:** Patient 5'2", weighs 143 lb. BMI is ~26.
- Plan:
- Explore diet history, ask patient to keep food intake diary.
 - Explore motivation to lose weight, set target for weight loss by next visit.
 - Schedule visit with dietitian.
 - Discuss exercise program, specifically, walking 30 minutes most days a week.
5. **Stress and housing insecurity:** Son-in-law with alcohol problem; daughter and grandchildren seeking refuge in patient's apartment, leading to tensions in these relationships. Patient also has financial constraints and describes spiritual duress with lack of social and spiritual support. Stress currently situational. No current evidence of depression (PHQ2 = 0).
- Plan:
- Explore patient's views on strategies to cope with stress.
 - Explore sources of support, including Al-Anon for daughter and financial counseling for patient. Refer to social work and discuss in interdisciplinary team meeting.
 - Refer to chaplain to discuss spiritual support systems
 - Continue to monitor for possible signs of depression.
6. **Occasional musculoskeletal low back pain:** Usually with prolonged standing. No history of trauma or motor vehicle accident. Pain does not radiate; no tenderness or motor-sensory deficits on examination. Doubt disc or nerve root compression, trochanteric bursitis, sacroiliitis.
- Plan:
- Review benefits of weight loss and exercises to strengthen low back muscles.
7. **Tobacco misuse:** One pack per day for 36 years. No signs of oral cancer on examination today. Seems precontemplative for smoking cessation in setting of multiple life stressors and progressive headaches.

Plan:

- Check peak flow or FEV₁/FVC on office spirometry to assess for obstructive lung disease.
- Discuss low-dose CT for lung cancer screening.
- Precontemplative at this point, but offered ongoing support moving forward should she change her mind and provided information resources regarding nicotine replacement therapy and oral medications to review. Can readdress after improvement of life stressors and relief from headaches.

8. **Murmur:** A II/IV midsystolic murmur was appreciated on examination. Given its location in the aortic position and the patient's age this most likely represents aortic sclerosis or stenosis. The patient has no shortness of breath, chest pain, or syncope to suggest severe aortic stenosis. Will monitor symptoms' examination and consider a transthoracic echocardiogram if the murmur changes in intensity or if she develops any symptoms.

9. **Health maintenance:** Last Pap smear 2018; mammogram, 2019; has never had a colonoscopy.

Plan:

- Referred for colonoscopy, prescribed prep medications and discussed use. Provided hand out with instructions and discussed using teach-back technique.
- Referred to dentist for oral cancer screening in light of smoking.
- Advise patient to move medications and caustic cleaning agents to locked cabinet above shoulder height. Urge patient to store handgun in a secured locked location, unloaded with trigger lock, and to store ammunition in a separate locked location.

The key characteristics included are the patient information (age) and the chief complaint (duration, quality, associated symptoms). Only the salient characteristics are included. For example, the chronic duration of 3 months rules out many acute life-threatening processes such as meningitis, subarachnoid hemorrhage, and stroke. The clinical context here is her history of migraines since childhood.

The key parts of the physical examination include pertinent positives (elevated blood pressure that might be related to hypertensive causes of headaches) and pertinent negatives (normal neurologic examination) that make serious space-occupying lesions causing increased intracranial pressure less likely.

Nausea and vomiting are discussed under "headache" on the problem list. Despite their different anatomic location, they are recognized as part of a cluster of clinical findings that are all related to a common diagnosis.

A single elevated blood pressure reading does not qualify as a diagnosis of hypertension. Therefore, this abnormal physical examination finding is reported as “elevated blood pressure” in the problem list.

Most likely the patient symptom of stress incontinence and the physical examination finding of cystocele are discussed together under a single diagnosis, as they are causally related.

See [Table 9-6](#). Screening for Depression: Patient Health Questionnaire (PHQ-9), in [Chapter 9](#), Cognition, Behavior, and Mental Status, p. 274.

See Stages of Behavioral Change in [Chapter 6](#), Health Maintenance and Screening, pp. 166–167.

RECORDING YOUR FINDINGS

Recall that your goal is to produce a clear, concise, but comprehensive report that documents key findings and communicates your assessment in a succinct format to clinicians, consultants, and other members of the health care team. Study [Box 5-10](#) and scrutinize the documentation of the physical examination findings. Note the standard format of the clinical record from *Summary Statement to Assessment and Plan* including *Health Maintenance*. Recall that the summary statement is the documented problem representation described previously in pp. 146–147. Also remember that how you organize your clinical data into the problem list is a result of your clinical reasoning. This was based on your differential diagnoses developed by considering the anatomic location, clustering of symptoms, time course, and patient characteristics (pp. 142–144). This section also provides how the list of problems in the Assessment is generated from the initial clinical information gathered during first step of the clinical reasoning process described previously on pp. 136–145.

See the documentation of Patient MN's health history in the Recording Your Findings section of [Chapter 3](#), Health History, pp. 103–106 and the physical examination in the Recording Your

Findings section of Chapter 4, Physical Examination, pp. 152–153.

PROGRESS NOTE AND PATIENT PROBLEM LIST IN THE ELECTRONIC HEALTH RECORD

The format of the office or hospital progress note is quite variable, but it should meet the same standards as the initial assessment. The note should be clear, sufficiently detailed, and easy to follow. It should reflect your clinical reasoning and delineate your assessment and plan. Be sure to learn the documentation standards for billing in your institution, because this can affect the detail and type of information needed in your progress notes. The progress note often follows the SOAP format: Subjective, Objective, Assessment, and Plan. You will see many other styles, some focused on the “patient-centered” record.³³

See Table 5-1 for an example of a progress note of a follow-up clinic visit.

Patient Problem List

After you complete the clinical record for the current patient encounter, it is good clinical practice to generate a *Patient Problem List* that summarizes the patient’s problems to be included on the patient’s summary page in the electronic health record (EHR). This list lives outside of any particular clinical note and includes *all of the patient’s significant problems*. In contrast, the *problem list* documented with the assessment and plan for a particular encounter includes *only those problems identified or addressed then*. When constructing a Patient Problem List, *list the most active and serious problems first and record their date of onset*. Some clinicians make separate lists for active and inactive problems; others make one list in order of priority. A good *Patient Problem List* helps you to individualize the patient’s care.

On follow-up visits, the *Patient Problem List* provides a quick summary of the patient’s clinical history and a reminder to review the status of problems

the patient may not mention. An accurate *Patient Problem List* allows better population management of patients, by using EHRs to track patients with specific problems, recall patients who are behind on appointments, and follow up on specific issues. The *Patient Problem List* also allows other members of the health care team to learn about the patient's health status at a glance.

A sample *Patient Problem List* for Patient MN is provided in [Box 5-11](#). You may wish to number each problem and use the number to refer to specific problems in subsequent notes.

Box 5-11. Patient Problem List: The Case of Patient MN

Date	Problem No.	Problem
8/25/20	1	Headaches probably migraine
	2	Elevated blood pressure
	3	Cystocele with occasional stress incontinence
	4	Overweight
	5	Social stress with housing insecurity
	6	Low back pain
	7	Tobacco use since age 18 years
	8	Murmur
	9	Allergy to ampicillin
	10	Health maintenance

Clinicians organize problem lists differently, even for the same patient. Problems can be symptoms, signs, past health events such as a hospital admission or surgery, or diagnoses. You might choose different entries from those above. Good lists vary in emphasis, length, and detail, depending on the clinician's philosophy, specialty, and role as a provider. Some clinicians would find this list too long. Others would be more explicit about "family stress" or "varicose veins."

The list illustrated in [Box 5-11](#) includes problems that need attention now, like Patient MN's headaches, as well as problems that need future observation and attention, such as her blood pressure and cystocele. Listing the allergy to ampicillin reminds you not to prescribe antibiotics in the penicillin family. Some symptoms do not appear on this list because they are

minor concerns and do not require attention during this visit. Problem lists with too many relatively insignificant items are distracting. If these symptoms increase in importance, they can be added at a later visit.

ORAL PRESENTATION

The *oral presentation* is a structured, accurate, and tailored account of the patient and the patient's clinical history. It serves as a primary means of communication between clinicians and the patient's other clinical teams. When done well, oral presentations can improve efficiency of patient care and serve as a forum for group learning.³⁴ Oral presentations should also be an expression of your clinical reasoning. The included information should inform the listener about your thinking process and differential diagnosis.³⁵

During your encounter with the patient, you will gather more data than necessary for your written note. The oral presentation further reduces information from your write-up to include only what is most relevant to your differential diagnosis and management of the patient's chief complaint. The oral presentation represents a distillation of the information in the written patient note (Fig. 5-3).

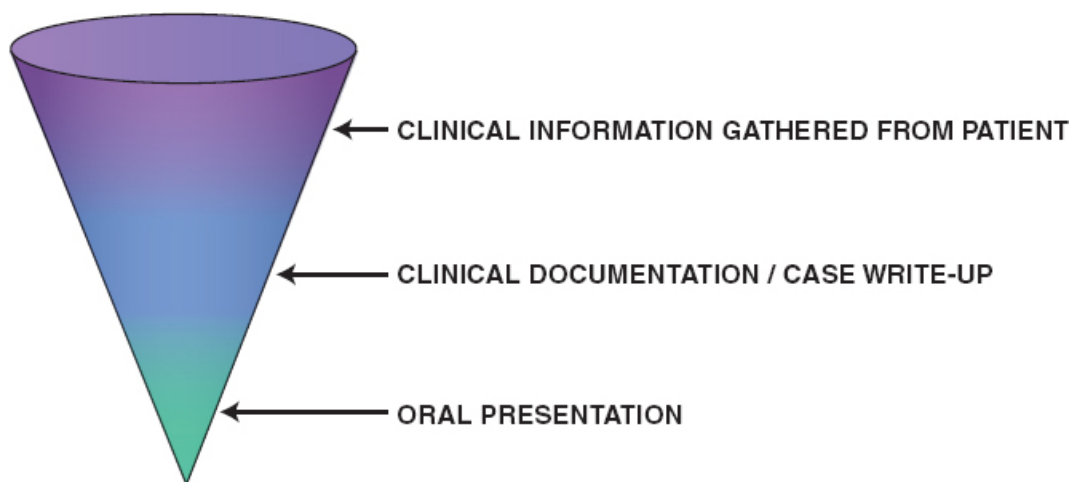

FIGURE 5-3. Reducing information to the essentials.

You should always obtain a comprehensive health history for the written note of a new patient in an inpatient clinical setting. However, any clinical

information obtained that is not relevant to explaining your differential diagnosis, you should omit it in the oral presentation, or you can simply report that these sets of information are “noncontributory.” The review of systems in particular should not be included in the oral presentation, as any relevant symptoms should already have been presented as pertinent positive symptoms within the History of Present Illness section of the oral presentation.³⁶ Also note that oral presentations will vary based on the expectations of the specific clinical audience, the amount of time available, the clinical service (e.g., medical vs. surgical), and the clinical setting.^{36–37} A suggested framework of a comprehensive oral presentation of a new patient is shown in [Box 5-12](#).³⁴

This framework is best applied to a comprehensive oral presentation of a new patient. The types of information and level of detail in other oral presentations, however, will vary depending on the context. For example, an oral presentation made on daily work rounds would focus on overnight events and key updates, followed by that day’s physical examination and any new diagnostic data, and finally an updated summary statement with assessment and plan. An oral presentation of a patient in the emergency room would focus almost exclusively on their chief complaint. A presentation made to a consulting clinician would focus on the specific question being asked of the consultant. In each case the structure of the oral presentation stems directly from its function.

Box 5-12. Guideline for Oral Patient Presentation: New Patient

Make a convincing case for the important problems, the differential, and the plan. Make it structured, organized, and targeted, as it should take only 3–5 minutes.

Opening Statement

- Briefly state the chief complaint and why patient was admitted.
- Include pointed and relevant historical information.

Source

- If indicated, briefly note if/why the patient cannot give reliable history.
- Note any information sources besides the patient.
- Unless you comment on the source, the patient will be assumed to be reliable.

Present Illness

- Use your differential diagnosis as a guide for what to include.

- Consider starting with: “. . . *usual state of health until . . .*.”
- Be chronologically organized and clear without analyzing.
- Remember the attributes of a chief complaint.
- Include elements of past history (with supporting studies and therapeutic interventions), medications, family history, social history (including psychosocial factors) that specifically contribute to the Present Illness.
- Include pertinent positives and negatives so the listener better understand your differential diagnosis.
- Only include ER course if it significantly affects/alters triage or immediate treatment decisions prior to the patient's coming to your care.

Other History

- Include important Past Medical History (with supporting history/data).
- Exclude minor diagnoses without impact on current care.
- Include important meds with doses of relevant ones. Omit unimportant medications.
- List allergies.
- Include focused Family History/Social History/Review of Systems. Do not repeat previously stated information.

Physical Examination

- Always include general appearance and specific vitals.
- Include pertinent elements of examination and any abnormal findings.
- Note the remainder as “unremarkable.”

Labs/Data

- Include pertinent or otherwise significant labs/studies.
- Start with basic blood tests first.
- It is appropriate to mention other tests as being “normal.”

Synthesis

- Consider beginning with: “*And in summary, . . .*.”
- Assess and synthesize, avoid regurgitating information.
- Demonstrate your thinking about the patient-specific differential diagnosis.
- If multiple issues present, weave together or discuss lesser issues in problem list.

Enumerated Problem List

- Start with most important problem first.
- Use most specific label for the problem you can.
- Avoid labeling a problem solely by its organ system.
- Include your understanding of the cause of the *problem*.
- *Include a diagnostic and/or therapeutic specific plan for addressing it.*

Source: Modified from Green EH et al. *Teach Learn Med.* 2005;17(3):263–267. Reprinted by permission of Taylor & Francis Ltd, <http://www.tandfonline.com>.

Table 5-1. Example of a Progress Note: The Case of Patient MN: Follow-Up Clinic Visit 1 Mo Later

10/25/20 1:00 PM

Source and Reliability:

Patient; excellent.

Chief Complaint:

Follow-up of migraine headaches.

MN is a 54-year-old female with a history of migraine headaches who returns after being seen a month ago with symptoms attributed to a recurrence of her migraine headaches. She was advised to cut back on caffeine and adopt stress-reduction techniques. She has had fewer headaches since reducing caffeine. She is now drinking decaffeinated coffee and has stopped drinking tea. She has joined a support group and started exercising to reduce stress. She is still having one to two headaches a month with some nausea, but they are less severe and generally relieved with 400 mg of ibuprofen. She denies any fever, stiff neck, associated visual changes, motor-sensory deficits, or paresthesias.

For her elevated blood pressure, she has been checking her blood pressure at home. It is running about 150/90. She is walking 30 minutes three times a week in her neighborhood and has reduced her daily caloric intake. She has been unable to stop smoking. She has been doing the Kegel exercises, but still has some leakage with coughing or laughing.

Medications: Ibuprofen 400 mg up to three times daily as needed for headache.

Allergies: Ampicillin causes rash.

Tobacco: One pack per day since age 18 years.

Physical Examination:

General Appearance: Overweight, middle-aged woman, who appears alert and somewhat deconditioned.

Vitals: Ht 157 cm (5' 2"). Wt 63 kg (140 lb). BMI 26. BP 150/90. HR 86 and regular. RR 16. Temp 36.8°C.

Skin: No suspicious nevi. **HEENT:** Normocephalic, atraumatic. Pharynx without exudates. Fundoscopic examination without papilledema **Neck:** Supple, without thyromegaly. **Lymph nodes:** No lymphadenopathy. **Lungs:** Resonant and clear to auscultation bilaterally. **CV:** carotid upstrokes brisk, no bruits. Good S₁, S₂. No murmurs heard today. No S₃, S₄.

Abdomen: Active bowel sounds. Soft, nontender, no hepatosplenomegaly. **Extremities:** Without edema. **Neuro:** Cranial nerves II–XII grossly intact.

Labs: Basic metabolic panel and urinalysis from 8/25/20 unremarkable. Hemoglobin A_{1c} 5.5%, and urine microalbumin/creatinine ratio of 15.

Assessment and Plan:

1. Migraine headaches—improved with reduction to one to two per month due to decreased caffeinated beverages and stress. Headaches are responding to ibuprofen.
 - Will defer daily prophylactic medication for now because patient is having fewer than three headaches per month and feels better.

- Affirm need to stop smoking and to continue exercise program.
 - Affirm patient's participation in support group to reduce stress.
 - 2. Hypertension—second measurement with elevation above goal at 150/90.
 - Discussed recommendation to start medication, as her blood pressure remained elevated despite improved exercise.
 - Will start with a calcium channel blocker as no indication for an ACE inhibitor, and a thiazide diuretic may worsen her urinary symptoms.
 - Patient to take blood pressure three times a week at home and bring recordings to next office visit.
 - 3. Cystocele with occasional stress incontinence—stress incontinence improved with Kegel exercises but still with some urine leakage. Urinalysis from last visit without signs of infection or hematuria.
 - Continue Kegel exercises and refer to gynecology to discuss additional options.
 - 4. Overweight—has lost ~4 lb.
 - Continue exercise.
 - Review diet history; affirm weight reduction.
 - 5. Stress and housing insecurity: She describes reductions in stress since joining her support group and expressed appreciation for the assistance of the chaplain and team social worker.
 - Continue to monitor for possible signs of depression.
 - 6. Occasional low back pain
 - No complaints today.
 - 7. Tobacco abuse—she did not review materials provided last visit and remains precontemplative.
 - Has pulmonary function test scheduled.
 - Has agreed to low-dose CT for lung cancer screening, referral placed.
 - 8. Health maintenance
 - Last Pap smear 2019 normal cytology.
 - Mammogram, 2019 BiRads2 (benign findings).
 - Colonoscopy scheduled for next month.
 - Has dental appointment.
-

REFERENCES

1. Peterson MC, Holbrook JH, Von Hales D, et al. Contributions of the history, physical examination, and laboratory investigation in making medical diagnoses. *West J Med*. 1992;156(2):163–165.
2. Hampton JR, Harrison MJ, Mitchell JR, et al. Relative contributions of history-taking, physical examination, and laboratory investigation to diagnosis and management of medical outpatients. *Br Med J*. 1975;2(5969):486–489.
3. McGee S. *Evidence-based Physical Diagnosis*. 3rd ed. Philadelphia, PA: Elsevier Saunders; 2012.

4. Schneiderman H, Aldo JP. *Bedside Diagnosis. An Annotated Bibliography of Literature on Physical Examination and Interviewing*. 3rd ed. Philadelphia, PA: American College of Physicians; 1997.
5. Kahneman D. *Thinking, Fast and Slow*. 1st ed. New York: Farrar, Straus and Giroux; 2011.
6. Cabrera D, Thomas JF, Wiswell JL, et al. Accuracy of 'My Gut Feeling:' comparing system 1 to system 2 decision-making for acuity prediction, disposition and diagnosis in an Academic Emergency Department. *West J Emerg Med*. 2015;16(5):653–657.
7. Kassirer J, Kopelman R WJ. *Learning Clinical Reasoning*. 2nd ed. Baltimore, MD: Lippincott Williams & Wilkins; 2010.
8. Kassirer JP. Teaching clinical reasoning: case-based and coached. *Acad Med*. 2010;85(7):1118–1124.
9. Norman GR, Eva KW. Diagnostic error and clinical reasoning. *Med Educ*. 2010;44(1):94–100.
10. Bowen JL. Educational strategies to promote clinical diagnostic reasoning. *N Engl J Med*. 2006;355(21):2217–2225.
11. Coderre S, Mandin H, Harasym PH, et al. Diagnostic reasoning strategies and diagnostic success. *Med Educ*. 2003;37(8):695–703.
12. Elstein AS, Schwartz A. Clinical problem solving and diagnostic decision making: selective review of the cognitive literature. *BMJ*. 2002;324(7339):729–732.
13. Norman G. Research in clinical reasoning: past history and current trends. *Med Educ*. 2005;39(4):418–427.
14. Mengel MB, Fields SA. *Introduction to Clinical Skills: A Patient-Centered Textbook*. New York, London: Plenum Medical Book; 1997.
15. Barrows HS, Pickell GC. *Developing Clinical Problem-Solving Skills: A Guide to More Effective Diagnosis and Treatment*. 1st ed. New York: W.W. Norton; 1991.
16. Weinstein A, Gupta S, Pinto-Powell R, et al. Diagnosing and remediating clinical reasoning difficulties: a faculty development workshop. *MedEdPORTAL*. 2017;13:10650.
17. Sackett DL. The rational clinical examination. A primer on the precision and accuracy of the clinical examination. *JAMA*. 1992;267(19):2638–2644.
18. Simel DL, Rennie D. *The Rational Clinical Examination: Evidence-Based Clinical Diagnosis*. New York: McGraw-Hill; 2009.
19. Guyatt G, Rennie D, Meade MO, et al. *Users' Guides to the Medical Literature: A Manual for Evidence-Based Clinical Practice*. 2nd ed. New York: McGraw-Hill; 2008.
20. Fletcher RH, Fletcher SW, Fletcher GS. *Clinical Epidemiology: The Essentials*. 5th ed. Baltimore, MD: Lippincott Williams & Wilkins; 2014.
21. Sharon SE. *Evidence-Based Medicine: How to Practice and Teach EBM*. Edinburgh: Elsevier/Churchill Livingstone; 2005. Print.
22. Collins RD. *Dynamic Differential Diagnosis*. Philadelphia, PA: Lippincott; 1981.
23. Schmidt HG, Rikers RM. How expertise develops in medicine: knowledge encapsulation and illness script formation. *Med Educ*. 2007;41(12):1133–1139.
24. Barry MJ, Edgman-Levitan S. Shared decision making—pinnacle of patient-centered care. *N Engl J Med*. 2012;366(9):780–781.

25. Croskerry P. When I say . . . cognitive debiasing. *Med Educ*. 2015;49(7):656–657.
26. Croskerry P, Singhal G, Mamede S. Cognitive debiasing 1: origins of bias and theory of debiasing. *BMJ Qual Saf*. 2013;22(Suppl 2):ii58–ii64.
27. Croskerry P, Singhal G, Mamede S. Cognitive debiasing 2: impediments to and strategies for change. *BMJ Qual Saf*. 2013;22(Suppl 2):ii65–ii72.
28. Croskerry P. The importance of cognitive errors in diagnosis and strategies to minimize them. *Acad Med*. 2003;78(8):775–780.
29. Klein JG. Five pitfalls in decisions about diagnosis and prescribing. *BMJ*. 2005;330(7494):781–783.
30. Bordage G, Bordage G. Prototypes and semantic qualifiers: from past to present. *Med Educ*. 2007;41(12):1117–1121.
31. Bordage G. Why did I miss the diagnosis? Some cognitive explanations and educational implications. *Acad Med*. 1999;74(10 Suppl):S138–S143.
32. Nendaz MR, Bordage G. Promoting diagnostic problem representation. *Med Educ*. 2002;36(8):760–766.
33. Donnelly WJ. Viewpoint: patient-centered medical care requires a patient-centered medical record. *Acad Med*. 2005;80(1):33–38.
34. Green EH, Hershman W, DeCherrie L, et al. Developing and implementing universal guidelines for oral patient presentation skills. *Teach Learn Med*. 2005;17(3):263–267.
35. Williams DE, Surakanti S. Developing oral case presentation skills: peer and self-evaluations as instructional tools. *Ochsner J*. 2016;16(1):65–69.
36. Green EH, DeCherrie L, Fagan MJ, et al. The oral case presentation: what internal medicine clinician-teachers expect from clinical clerks. *Teach Learn Med*. 2011;23(1):58–61.
37. Edwards JC, Brannan JR, Burgess L, et al. Case presentation format and clinical reasoning: a strategy for teaching medical students. *Med Teach*. 1987;9(3):285–292.

CHAPTER 6

Health Maintenance and Screening

The Bates' suite offers these additional resources to enhance learning and facilitate understanding of this chapter:

- *Bates' Pocket Guide to Physical Examination and History Taking*, 9th edition
- *Bates' Visual Guide to Physical Examination*
- thePoint online resources, for students and instructors:
<http://thepoint.lww.com>

CONCEPT OF PREVENTIVE CARE

Advances in preventive health care in the past 50 years have resulted in a tremendous decline in the incidence of debilitating common illnesses. Increasing knowledge and acceptance of health maintenance and disease prevention measures by patients have greatly facilitated and improved healthcare delivery by clinicians. As you proceed through your training, you will soon realize that many clinical conditions are largely preventable. Counseling your patients to eat a healthy diet, to exercise regularly, to avoid tobacco, and to receive preventive services such as cancer screenings, preventive visits, and vaccinations are just a few examples of ways you can help them maintain and promote their overall health and well-being. The promotion of health, as the World Health Organization has stated in its *Ottawa Charter for Health Promotion*, “enables patients to increase their control over, and improve, their health.”¹

Also see the discussion of the Determinants of Health in Chapter 1, *Approach to the Clinical Encounter*, pp. 18–19.

Chapter Content Guide

- Guideline Recommendations
 - U.S. Preventive Services Task Force Approach
 - Grading of Recommendations, Assessment, Development, and Evaluation
- Screening
 - Basic Approach to Screening
- Behavioral Counseling
 - Motivational Interviewing
- Immunizations
- Screening Guidelines for Adults
 - Screening for Unhealthy Weight and Diabetes Mellitus
 - Screening for Substance Use Disorders, Including Misuse of Prescription and Illicit Drugs
 - Screening for Intimate Partner Violence, Domestic Violence, Elder Abuse, and Abuse of Vulnerable Adults
- Counseling Guidelines for Adults
 - Weight Loss
 - Healthful Diet and Physical Activity
- Screening and Counseling Guidelines for Adults
 - Unhealthy Alcohol Use
 - Tobacco Use
 - Sexually Transmitted Infections
- Immunization Guidelines for Adults
 - Influenza Vaccine
 - Pneumococcal Vaccine
 - Varicella Vaccine
 - Herpes Zoster Vaccine
 - Tetanus, Diphtheria, Pertussis Vaccine
 - Human Papillomavirus Vaccine
 - Hepatitis A Vaccine
 - Hepatitis B Vaccine
- Preventive Care in Special Populations

■ Disease-Specific Recommendations

Throughout this text, you will find health promotion recommendations based on guidelines issued by professional organizations such as the U.S. Preventive Services Task Force (USPSTF)—an independent, volunteer panel of experts in prevention and evidence-based medicine who base their recommendations on a rigorous review of existing peer-reviewed evidence.² USPSTF guidelines consider the quality of the evidence, assess the balance of benefits and harms of the preventive service, and rate the strength of the recommendation. There are recommendations for *primary prevention*, which are interventions designed to prevent disease.² Primary prevention strategies include immunizations, chemoprevention, medical procedures, and behavioral counseling. This chapter also discusses recommendations for *secondary prevention*, which are interventions (screening tests) designed to find disease or disease processes at an early stage when the patient has not yet manifested any signs or symptoms (*asymptomatic*) of the condition. The rationale for secondary prevention is that treating an early-stage disease is often more effective than treating disease at a later more advanced stage.

GUIDELINE RECOMMENDATIONS

Guidelines are practice recommendations issued by professional organizations that should be rigorously developed and trustworthy.³ There are many approaches for rating the strength of recommendations and we will discuss several grading systems that make recommendations based on the highest levels of scientific evidence evaluating the benefits and harms of a preventive service.

U.S. Preventive Services Task Force Approach

The USPSTF assigns 1 of 5 ratings to its recommendations (Box 6-1).

Box 6-1. U.S. Preventive Service Task Force (USPSTF) Ratings: Grade Definitions and Implications for Practice⁴

Grade	Definition	Suggestions	for
-------	------------	-------------	-----

		Practice
A	The USPSTF recommends the service. There is high certainty* that the net benefit is substantial.	Offer or provide this service.
B	The USPSTF recommends the service. There is high certainty that the net benefit is moderate or there is moderate certainty that the net benefit is moderate to substantial.	Offer or provide this service.
C	The USPSTF recommends selectively offering or providing this service to individual patients based on professional judgment and patient preferences. There is at least moderate certainty that the net benefit is small.	Offer or provide this service for selected patients depending on individual circumstances.
D	The USPSTF recommends against the service. There is moderate or high certainty that the service has no net benefit or that the harms outweigh the benefits.	Discourage the use of this service.
I	The USPSTF concludes that the current evidence is insufficient to assess the balance of benefits and harms of the service. Evidence is lacking, of poor quality, or conflicting, and the balance of benefits and harms cannot be determined.	If the service is offered, patients should understand the uncertainty about the balance of benefits and harms.

*Certainty is defined as the “likelihood that the USPSTF assessment of the net benefit of a preventive service is correct.” The *net benefit* is defined as benefit minus harm of the preventive service as implemented in a general, primary care population.

It also assigns a level of certainty regarding net benefit (Box 6-2). The USPSTF tracks the medical literature and conducts periodic systematic evidence syntheses to determine whether its recommendations need to be updated.

Box 6-2. U.S. Preventive Services Task Force Levels of Certainty Regarding Benefit⁴

Level of Certainty	Description
High	The available evidence usually includes consistent results from well-designed, well-conducted studies in representative primary care populations. These studies assess the effects of the preventive service on health outcomes. This conclusion is therefore unlikely to be strongly affected by the results of future studies.
Moderate	The available evidence is sufficient to determine the effects of the preventive service on health outcomes, but confidence in the estimate is constrained by

such factors as:

- The number, size, or quality of individual studies.
- Inconsistency of findings across individual studies.
- Limited generalizability of findings to routine primary care practice.
- Lack of coherence in the chain of evidence.

As more information becomes available, the magnitude or direction of the observed effect could change, and this change may be large enough to alter the conclusion.

Low

The available evidence is insufficient to assess effects on health outcomes. Evidence is insufficient because of:

- The limited number or size of studies.
- Important flaws in study design or methods.
- Inconsistency of findings across individual studies.
- Gaps in the chain of evidence.
- Findings not generalizable to routine primary care practice.
- Lack of information on important health outcomes.

More information may allow estimation of effects on health outcomes.

Grading of Recommendations, Assessment, Development, and Evaluation

The Grading of Recommendations, Assessment, Development, and Evaluation (GRADE) process rates the quality of the evidence and grades the strength of recommendations in clinical guidelines.⁵ Developed by an international group of guideline writers and evidence experts, the primary goals of GRADE are to (1) clearly separate the quality of the evidence and the strength of the recommendations and (2) provide clear, pragmatic interpretations of strong versus weak recommendations.

High-quality evidence that the benefits of an intervention outweigh the harms warrants a strong recommendation and suggests that further research is unlikely to change confidence in the estimated effect. Meanwhile, uncertainty about the trade-offs between benefits and harms (e.g., due to low-quality evidence or closely balanced risks and benefits) warrants a weak recommendation.

SCREENING

Basic Approach to Screening

Screening involves testing to identify asymptomatic patients with early-stage disease or precursors to disease who could benefit from early treatment. Some of the criteria for considering whether to implement a screening program, based on a monograph by the World Health Organization and subsequently modified by others, are shown in [Box 6-3](#).^{6–8} Most screening programs target common diseases that have substantial morbidity and mortality, such as cancers, diabetes, chronic viral infections, substance abuse, and cardiovascular disease (CVD). However, sometimes screening programs target a rare disease, such as phenylketonuria in newborns, because detection is based on a simple blood test and avoiding products with phenylalanine can prevent disease complications. There should be a sufficiently long period when disease can be detected at an early stage and when treatment can be more effective and/or easy to deliver compared to when the disease is clinically detected. Screening tests should be widely available; acceptable to patients in terms of safety, convenience, and cost; and be accurate. [Chapter 7](#), Evaluating Clinical Evidence provides more information about test accuracy, addressing topics such as sensitivity, specificity, predictive values, likelihood ratios, and reliability. Effective treatments for clinically detected disease should be widely available and acceptable.

Box 6-3. When Does It Make Sense to Consider Screening for a Disease or Condition?

- When a disease or condition causes substantial public health burden.
- When the natural history is well understood and there is a recognized latent or early symptomatic stage.
- When screening tests are available, acceptable, and accurate.
- When treatment for patients with clinically detected disease is available, acceptable, and more effective when delivered at the time of screening diagnosis.
- When screening programs are cost-effective.
- When net health benefits of screening outweigh the harms.

In determining whether to recommend a screening program, organizations such as the USPSTF will weigh the evidence for benefit and harm ([Box 6-4](#)). The strongest evidence comes from randomized trials where patients are randomly assigned to receive either screening or usual care and followed—often for many years—to look for differences in disease survival ([Fig. 6-1](#)).

Box 6-4. Benefits and Harms of Screening⁹

Benefits	Harms
<ul style="list-style-type: none">▪ Mortality reduction▪ Morbidity reduction▪ Reassurance	<ul style="list-style-type: none">▪ False-positive results that can cause anxiety and lead to additional testing▪ Overdiagnosis of low-risk disease that will never cause any clinical problems but may lead to overtreatment▪ False reassurance from false-negative tests▪ Pain or discomfort from diagnostic tests▪ Incidental findings leading to additional tests and treatments▪ Complications from treating disease

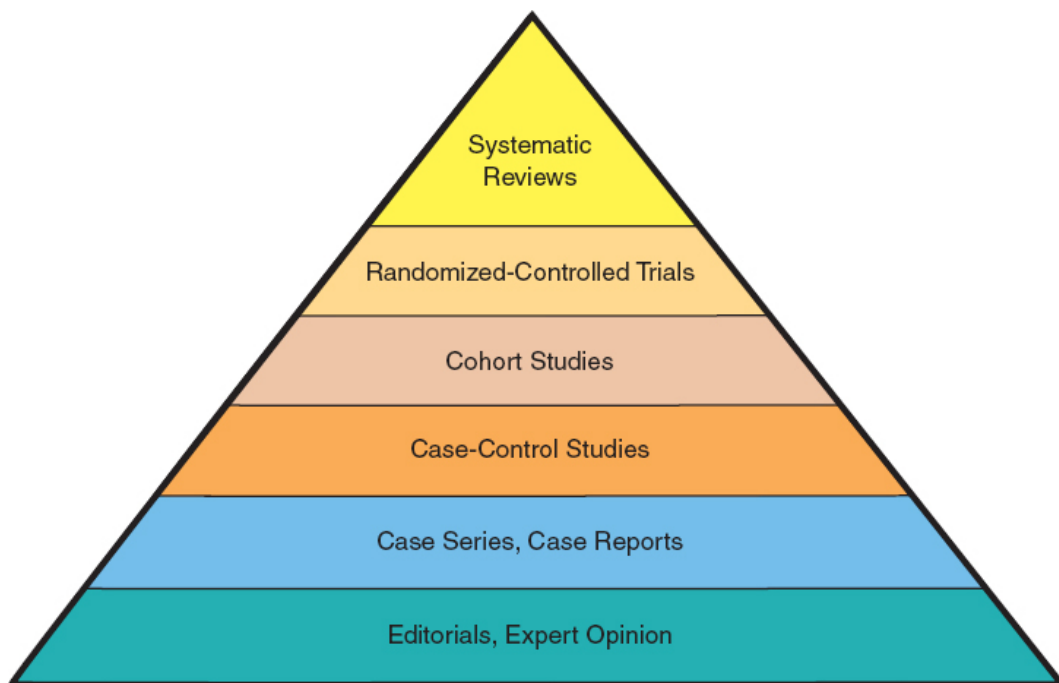

FIGURE 6-1. Evidence pyramid showing strength of study types. (Adapted from Sackett DL et al. *Evidence-Based Medicine: How to Practice and Teach EBM*. 2nd ed. Churchill Livingstone; 2000. Copyright © 2000 Elsevier. With permission.)

Observational studies, which compare outcomes between patients who receive screening and those who do not, are subject to important biases (Box 6-5).

See Chapter 7, Evaluating Clinical Evidence, for further discussion of biases affecting evidence, pp. 205–208.

Box 6-5. Potential Biases with Studies Evaluating Screening

Bias	Explanation of Bias
Selection bias	People who voluntarily undergo screening may be different from those who do not. These people may be healthier than the general population and likely to have better survival even without screening (“healthy volunteers”).
Lead-time bias	Occurs when a screening test finds a disease at an early stage, but early treatment does not actually prolong life expectancy. The “survival” benefit is an artifact of earlier detection.
Length-time bias	Occurs because screening preferentially detects asymptomatic patients with slower-growing disease while patients with faster-growing disease are more likely to present with clinical symptoms. In comparing outcomes, the patients with screening-detected disease, which are likely to be less aggressive than diseases found during clinical care, will appear to have a better survival.

BEHAVIORAL COUNSELING

One of the most important skills of an effective clinician is being able to help patients make behavioral changes. You can support a healthy lifestyle by counseling patients to exercise and follow healthy diets and to avoid unhealthy habits related to tobacco, alcohol, drugs, and unsafe sexual practices. However, changing behaviors is difficult and an important first step is to understand where patients are in terms of thinking about change. A useful model characterizing patients who should be adopting healthy behaviors or stopping unhealthy behaviors is the Prochaska and DiClemente *Transtheoretical* or *Stages of Behavioral Change Model*, as shown in [Box 6-6](#).¹⁰ In this model, behavior change is conceptualized as a process that unfolds over time and involves progression through a series of five stages: *precontemplation*, *contemplation*, *preparation*, *action*, and *maintenance* ([Fig. 6-2](#)).¹¹ Patients do not always move through the stages of change in a linear manner and may recycle depending on their level of motivation and self-efficacy. For example, patients in the maintenance stage work hard to practice a new and healthier behavior but may revert back to their old behaviors (*relapse*).¹² Try to identify where your patient is in this continuum and tailor your interventions to your patient’s readiness and self-efficacy to make lifestyle changes.

Box 6-6. Transtheoretical Model for Behavioral Change^{11–13}

Stage	Description	Statement
Precontemplation	Patients have no intention to change behavior in the foreseeable future. They are often unaware of their problems.	<i>"I do not think that I need to change any behaviors"</i>
Contemplation	Patients are aware that a problem exists and are seriously thinking about overcoming it. No commitment has been made to take action.	<i>"I'm concerned about my behavior, but not ready to make any changes now"</i>
Preparation	Patients have expressed intention to take action soon and are reporting small behavioral changes.	<i>"I'm ready to change my behavior now"</i>
Action	Patients modify their behavior to overcome their problems.	<i>"I'm changing my behavior now"</i>
Maintenance	Patients continue their action for behavioral change and work to prevent relapse.	<i>"I've changed my behavior"</i>
Relapse [*]	Cessation of behavioral changes and patients revert to old behavior.	<i>"I've returned to my old behavior"</i>

^{*}Not a stage in itself but rather the "return from action or maintenance to an earlier stage."¹⁴

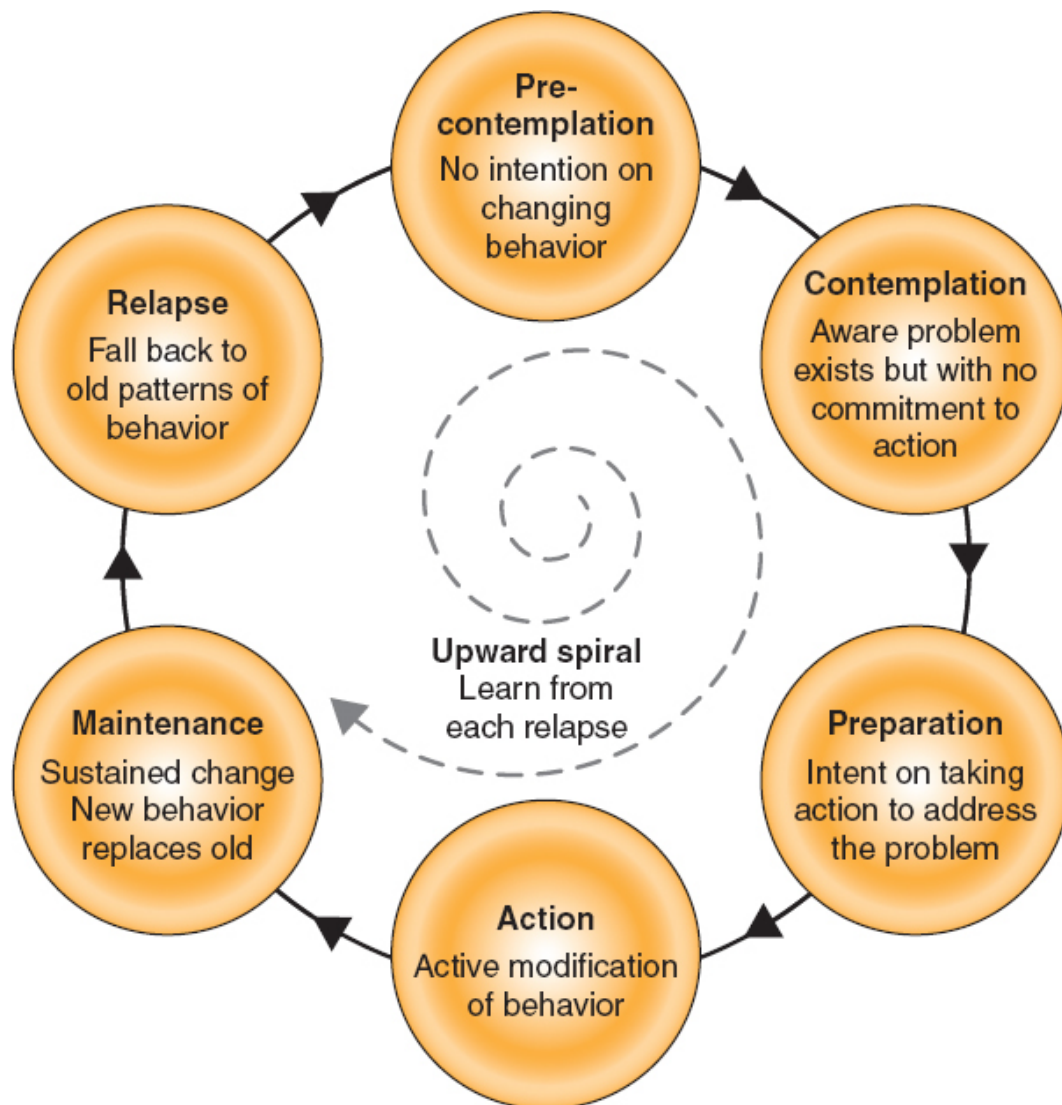

FIGURE 6-2. Transtheoretical Model for Behavioral Change. (Adapted with permission from Prochaska JO, DiClemente CC. *J Consult Clin Psychol.* 1983;51(3):390–395. Copyright © 1983 American Psychological Association.)

Motivational Interviewing

An effective strategy for patients in the precontemplative or contemplative stages is *motivational interviewing*. As defined by its originators, “motivational interviewing is a collaborative conversation style for strengthening a person’s own motivation and commitment to change.”¹⁵ This approach can effectively support behavioral changes to improve health outcomes such as glucose control, weight management, and physical activity, and particularly in the area of substance use disorders.¹⁶ Motivational

interviewing is a “person-centered counseling style for addressing the common problem of ambivalence about change.” Motivational interviewing acknowledges that persons are the experts on themselves and seeks to understand their perspectives about a given behavior in order to evoke their motivation and to arrive at an agenda for making positive behaviors changes. The style of motivational interviewing is guiding and collaborative, and “lies between and incorporates elements of *directing* and *following* styles.” [Box 6-7](#) highlights some of the core skills for drawing out your patients’ ideas and solutions.

Box 6-7. Guiding Style of Motivational Interviewing¹⁷

- **“Ask”** open-ended questions—invite the patient to consider how and why they might change
- **“Listen”** to understand your patient’s experience—“capture” their account with brief summaries or reflective listening statements such as “quitting smoking feels beyond you at the moment”; this expresses empathy, encourages the patient to elaborate, and is often the best way to respond to resistance
- **“Inform”**—by asking permission to provide information, and then asking what the implications might be for the patient.

Specific communication and interpersonal techniques utilized in basic motivational interviewing such as the use of open-ended questions, reflective listening, use of empathic statements, and summarizing are discussed in [Chapter 2](#), Interviewing, Communication, and Interpersonal Skills, pp. 69–70. Advanced motivational interviewing techniques are beyond the scope of this book.

The Health Promotion and Counseling Sections on *counseling* for various conditions and diseases are found throughout the book.

See p. 176 for when clinicians can use *screening* questions and tests to identify at-risk patients and then provide effective *behavioral counseling* and *prevention* strategies.

IMMUNIZATIONS

Vaccines are a cornerstone of public health and their use has significantly contributed to the prevention and control of infectious diseases everywhere.¹⁸ *Immunization* denotes the process of inducing or providing immunity by administering an immunobiologic. Immunization can be active or passive. Although often used interchangeably, the terms vaccination and immunization are not synonymous. The administration of an immunobiologic cannot be equated automatically with development of adequate immunity.¹⁹ Benefits of immunization are not limited to the vaccinated individual but also include promotion of *herd immunity* for the population at large, including nonimmunized persons and those with waning immunity or who may not have fully responded to prior vaccination.²⁰

The recommendations for *immunization* are found in the regional examination chapters throughout this book.

SCREENING GUIDELINES FOR ADULTS

Screening guidelines for adults include:

- Unhealthy weight and diabetes mellitus
- Substance use disorders, including misuse of prescription and illicit drugs
- HIV infection
- Screening for intimate partner violence (IPV), elder abuse, and abuse of vulnerable adults

Screening for Unhealthy Weight and Diabetes Mellitus

Box 6-8 provides statistics about unhealthy weight and diabetes mellitus.

Box 6-8. Facts about Unhealthy Weight and Diabetes Mellitus²¹

- Nearly 38% of U.S. adults are obese, including about 8% who are severely obese.
- The prevalence of obesity is highest among non-Hispanic black females (56.9%) and Hispanic females (45.7%). The lowest prevalence is among Asian males (11.2%) and Asian females (11.9%).

- Overweight and obesity are associated with a 20% increased risk for all-cause mortality.
- An estimated 23.4 million U.S. adults have diagnosed diabetes and 7.6 million adults have undiagnosed diabetes. The prevalence varies by sex and race/ethnicity.
- Diabetes is a major risk factor for cardiovascular disease and was either a cause or contributor to more than 330,000 deaths in 2015.

The body mass index (BMI), which is a person's weight divided by the square of their height, is routinely measured at primary care visits. BMI is often used to screen for being overweight ([Box 6-9](#)).²¹

Box 6-9. Classification of Weight by Body Mass Index (BMI)²²

BMI (kg/m ²)	Weight Status
<18.5	Underweight
18.5 to <25	Normal or healthy
25.0 to <30	Overweight
30.0 to <35	Obesity class 1
35 to <40	Obesity class 2
≥40	Obesity class 3 (severe)

Although BMI does not directly measure body fat, it is correlated with percentage of body fat and body fat mass as determined by more direct measures. Furthermore, a high BMI is associated with sleep apnea, nonalcoholic fatty liver disease, osteoarthritis, CVD, and metabolic disorders, including dyslipidemia and type 2 diabetes. Because diabetes is an important modifiable risk factor for CVD, the USPSTF has issued a grade B recommendation to screen for abnormal blood glucose in overweight or obese adults aged 40 to 70 years.²³ The diagnosis of type 2 diabetes can be made based on repeated measures of hemoglobin A1c levels $\geq 6.5\%$, fasting blood glucose ≥ 126 mg/dL, or an oral glucose tolerance test result ≥ 200 mg/dL.

Screening for Substance Use Disorders, Including Misuse of Prescription and Illicit Drugs

[Box 6-10](#) provides statistics about substance use disorders.

Box 6-10. Facts about Substance Use Disorders

- The 2017 National Survey on Drug Use and Health report (NSDUH)²⁴ estimated that 30.5 million Americans used an illicit drug during the month before the survey, including:
 - 26 million marijuana users,
 - 3.2 million users of prescription drugs for nonmedical indications, and
 - 2.2 million users of cocaine.
- An estimated 7.5 million people met DSM-IV criteria for having at least one illicit drug disorder.
- Drug overdoses accounted for 70,237 deaths in 2017 with more than two thirds involving opioids.²⁵
- 36 million persons (13.6%) age 12 or older have misused pain relievers in their lifetime.
- Opioid-related death rates have been increasing in recent years, mostly due to synthetic opioids such as fentanyl and heroin; the rate of death from prescription opiates has leveled off.

According to the Fifth Edition of the *Diagnostic and Statistical Manual of Mental Disorders (DSM-5)*, substance use disorders are characterized by “clinically significant impairments in health, social function, and impaired control over substance use and are diagnosed through assessing cognitive, behavioral, and psychological symptoms.”²⁶ The National Institute on Drug Abuse (NIDA) recommends first asking a highly sensitive and specific single question: “*How many times in the past year have you used an illegal drug or used a prescription medication for nonclinical reasons?*”^{27,28} If the response is positive, ask specifically about nonclinical use of illicit and prescription drugs: “*In your lifetime have you ever used: marijuana; cocaine; prescription stimulants; methamphetamines; sedatives or sleeping pills; hallucinogens like lysergic acid diethylamide (LSD), ecstasy, mushrooms . . . ; street opioids like heroin or opium; prescription opioids like fentanyl, oxycodone, hydrocodone . . . ; or other substances.*” For those answering yes, a series of further questions is recommended.

Once you identify substance abuse, probe further with questions like, “*Are you always able to control your use of drugs?*” “*Have you had any bad reactions?*” “*What happened . . . Any drug-related accidents, injuries, or arrests? Job or family problems?*” “*Have you ever tried to quit? Tell me about it.*” Depending upon their risk level, patients may require referral for further treatment.

However, the USPSTF concluded in 2008 that evidence was insufficient to recommend screening for illicit drug use. Available standardized questionnaires are valid and reliable, but the clinical utility of using these instruments in primary care settings is uncertain. The USPSTF guideline is currently being reviewed and updated.

Screening for IPV, Domestic Violence, Elder Abuse, and Abuse of Vulnerable Adults

Box 6-11 provides statistics about IPV and other types of abuse.

Box 6-11. Facts about Intimate Partner Violence and Abuse of Older or Vulnerable Adults

- The Centers for Disease Control and Prevention (CDC) reports that more than 1 in 3 U.S. women and about 1 in 3 U.S. men experience IPV during their lifetime.²⁹
- Overall, 21% of women experienced severe physical violence during their lifetime, compared to 15% of men.
- Homicide is one of the leading causes of death for women younger than 45 years. More than half of all female homicides (55.3%) with known circumstances were IPV related.³⁰
- A 2008 national survey of adults ages 60 and older found that 1 in 10 reported abuse or potential neglect in the past year.³¹

IPV and abuse of older or vulnerable adults are common problems in the United States, though often undetected. The USPSTF defines *intimate partner violence* as the “physical violence, sexual violence, psychological aggression (including coercive tactics, such as limiting access to financial resources), or stalking by a romantic or sexual partner, including spouses, boyfriends, girlfriends, dates, and casual ‘hookups.’”³² The term *elder abuse* refers to “acts” whereby a trusted person (e.g., a caregiver) causes or creates risk of harm to an older adult.³³ *Vulnerable adult* is generally defined as “a person who is or may be mistreated and who, because of age, disability, or both, is unable to protect himself or herself.”

Sensitive interviewing is essential, since, even with skilled inquiry, only 25% of patients disclose their abuse experience.^{34,35} Screening for IPV can begin with general “normalizing” questions: “*Because abuse is common in*

many lives of my patients, I've begun to ask about it routinely.” “Are there times in your relationships that you feel unsafe or afraid?” “Have you ever been hit, kicked, punched, or hurt by someone you know?”

The USPSTF recommends several screening instruments, including the Humiliation, Afraid, Rape, Kick (HARK); Hurt, Insult, Threaten, Scream (HITS); Extended-HITS (E-HITS); Partner Violence Screen (PVS); and Woman Abuse Screening Tool (WAST). The sensitivity of these tests ranged from 64% to 87% while specificity ranged from 80% to 95%. Effective interventions following screen-detected IPV include ongoing delivery of support services, including counseling and home visits. The USPSTF has issued a grade B recommendation to screen for IPV among women of reproductive age and refer those screening positive to support services.³² However, they found insufficient evidence (I statement) to determine whether to recommend screening for abuse and neglect in all older or vulnerable adults.

See Box 3-9, Clues to Physical and Sexual Abuse in Chapter 3, Health History, p. 93; Chapter 25, Children: Infancy through Adolescence, Table 25-11, Physical Signs of Sexual Abuse, p. 1073; and Chapter 26, Pregnant Woman, for intimate partner violence during pregnancy, pp. 1108–1109.

COUNSELING GUIDELINES FOR ADULTS

Counseling guidelines for adults include:

- Weight loss
- Healthful diet and physical activity

Weight Loss

The USPSTF supported (B recommendation) intensive, multicomponent behavioral interventions to prevent cardiovascular disease (CVD) in adults with a BMI ≥ 30 and adults with a BMI 25 to <30 with CVD risk factors (hypertension, dyslipidemia, abnormal blood glucose levels) (Box 6-12).³⁶ The USPSTF found that effective intensive behavioral interventions, which

combined dietary changes with increased physical activity, could result in a 5% or greater weight loss. These interventions, which often lasted for 1 to 2 years, commonly included elements of self-monitoring weight, tools to support and maintain weight loss (e.g., pedometers, food scales, or exercise videos), and motivational counseling sessions.

Box 6-12. USPSTF Recommendations for Behavioral Counseling for Weight Loss

BMI (kg/m ²)	No Hypertension, Dyslipidemia, or Abnormal Blood Glucose Levels	Hypertension, Dyslipidemia, or Both	Abnormal Glucose or Diabetes	Blood Levels
Comorbidity				
Normal weight (BMI 18.5 to <25)	Individualize the decision to provide or refer to behavioral counseling	Individualize the decision to provide or refer to behavioral counseling	Provide or refer to intensive behavioral counseling	
Overweight (BMI 25 to <30)	Individualize the decision to provide or refer to behavioral counseling	Provide or refer to intensive behavioral counseling	Provide or refer to intensive behavioral counseling	
Obese (BMI ≥30)	Provide or refer to intensive behavioral counseling	Provide or refer to intensive behavioral counseling	Provide or refer to intensive behavioral counseling	

Source: U.S. Preventive Services Task Force; et al. *JAMA*. 2018;320(11):1163–1171.

To promote optimal patient weight and nutrition, adopt the approach outlined in [Box 6-13](#).

Box 6-13. Steps to Promote Optimal Weight

1. Measure BMI and waist circumference;
 - Adults with a BMI ≥25 kg/m², men with waist circumferences >40 in, and women with waist circumferences >35 in are at increased risk for heart disease and obesity-related diseases.
 - Measuring the waist-to-hip ratio (waist circumference divided by hip circumference) may be a better risk predictor for individuals older than 75 years. Ratios >0.95 in men and >0.85 in women are considered elevated.

2. Determine additional risk factors for cardiovascular diseases, including smoking, high blood pressure, high cholesterol, physical inactivity, and family history.
3. Assess dietary intake.
4. Assess the patient's motivation to change.
5. Provide counseling about nutrition and exercise.

A key element of effective counseling is working with the patient to set reasonable goals (Box 6-14). A 5% to 10% weight loss is realistic and proven to reduce risk of diabetes and other obesity-associated health problems. Educate your patients about common roadblocks to sustained weight loss: hitting a plateau due to feedback physiologic systems that maintain body homeostasis; poor adherence to diet due to increasing hunger over time as weight declines; and inhibition of leptin, a protein cytokine secreted and stored in fat cells that modulates hunger. A safe goal for weight loss is 0.5 to 2 lb per week.

Box 6-14. Strategies That Promote Weight Loss

- The most effective diets combine realistic weight loss goals with exercise and behavioral reinforcements.
- Encourage patients to walk 30 to 60 minutes 5 or more days a week, or a total of at least 150 minutes a week.
- The total calorie deficit goal, usually 500 to 1,000 kilocalories a day, is more important than the type of diet. Since many types of diets have been studied and appear to confer similar results, support the patient's preferences as long as they are reasonable.
- Encourage proven behavioral habits such as portion-controlled meals, meal planning, food diaries, and activity records.
- Follow professional guidelines for pharmacologic therapies and surgical procedures in patients having high weights and morbidities who do not respond to conventional treatment.
- Reducing weight by even 5% to 10% can improve blood pressure, lipid levels, and glucose tolerance, and reduce the risk of diabetes or hypertension.

The National Heart, Lung, and Blood Institute and the Agency for Healthcare Research and Quality have issued evidence-based recommendations for managing overweight and obesity in adults who do not respond to intensive behavioral interventions, including with pharmacotherapy and bariatric surgical procedures.^{37,38}

Healthful Diet and Physical Activity

In order to help reduce the risk for cardiovascular disease (CVD), clinicians should offer behavioral counseling to promote a healthful diet and physical activity to adults who are overweight or obese and who have at least one other known risk factor for CVD. Clinicians, however, should individualize the decision to offer behavioral counseling to nonobese patients without specific risk factors for CVD.

Healthful Diet.

You should be well informed about diet and nutrition as you counsel patients who are overweight, especially in light of the many and often contradictory diet options in the popular press. A heart-healthy diet is rich in vegetables, fruits, fiber, and whole grains and is low in salt, red and processed meats, and saturated fats. The U.S. Department of Agriculture released the 2015–2020 dietary guidelines to help clinicians and patients address the obesity epidemic more effectively.³⁹ Key recommendations include:

- Limiting sodium intake to <2,300 mg/day since excess sodium intake can lead to hypertension, a major risk factor for CVD.
- Limiting added sugars and saturated fats each to ≤10% of total calories.
- Alcohol, if consumed, should be consumed in moderation.

See Chapter 8, General Survey, Vital Signs, and Pain, for discussion of hypertension and dietary sodium, pp. 215–237, and discussion of counseling on unhealthy alcohol use on pp. 176–177.

The U.S. Department of Agriculture has also issued the “10 Tips: Choose MyPlate” to provide additional dietary guidance (Box 6-15 and Fig. 6-3).⁴⁰

Box 6-15. 10 Tips: Choose MyPlate

1. Find your healthy eating style
2. Make half your plate fruits and vegetables
3. Focus on whole fruits
4. Vary your veggies
5. Make half your grains whole grains
6. Move to low-fat or fat-free milk or yogurt
7. Vary your protein routine
8. Drink and eat beverages and foods with less sodium, saturated fat, and added sugars

9. Drink water instead of sugary drinks
10. Everything you eat and drink matters

Source: ChooseMyPlate. USDA Center for Nutrition Policy & Promotion. Available at <https://www.choosemyplate.gov/>. Accessed May 10, 2019.

FIGURE 6-3. Rate your plate. (From [choosemyplate.gov](https://www.choosemyplate.gov/).)

Physical Activity.

The 2018 *Physical Activity Guidelines for Americans* is an evidence-based report that highlights the benefits of physical activity, including reducing risks for early death, CVD, hypertension, type 2 diabetes, breast and colon cancer, obesity, osteoporosis, falls, and depression (Box 6-16).⁴¹ Physical activity also helps improve cognition and functional capacity in older adults. In 2015, about 50% of adults 18 and over met the federal physical activity guidelines for aerobic activity, though only about 21% met guidelines for both aerobic and muscle-strengthening activity.⁴²

Box 6-16. Physical Activity Guidelines for Americans⁴¹

- Adults should do at least 150 to 300 minutes of moderate-intensity aerobic activity or 75 to 150 minutes of vigorous-intensity aerobic activity each week.⁴¹
- Moderate- or greater-intensity *muscle-strengthening activity* that involves all major muscle groups on 2 or more days a week.
- Greater health benefits can be achieved by increasing the frequency, duration, and/or intensity of physical activity.

- Adults should avoid being sedentary; doing any amount of moderate-to-vigorous intensity physical activity has health benefits.
- Older adults should also engage in balance training activities.

The report includes guidelines to help sedentary people gradually build up their activity level, starting with even brief episodes of exercise such as climbing a few flights of stairs or parking further away from their place of work or shopping. Inactive adults should start with lower-intensity activities and gradually increase how often and how long they perform these activities — “*start low and go slow.*” Clinicians should assess patients with chronic pulmonary, cardiac, or musculoskeletal conditions to determine the appropriate types and amounts of activity.

The USPSTF recommends referring adults with a body mass index of 30 or more to intensive, multicomponent behavioral interventions (grade B).^{36–43} However, it recommends individualizing decisions about referring adults without cardiovascular risks for behavioral counseling to promote physical activity suggesting that counseling might be beneficial for persons motivated to make behavioral changes (see [Box 6-6](#), p. 167).⁴³

SCREENING AND COUNSELING GUIDELINES FOR ADULTS

Screening and counseling guidelines for adults include:

- Unhealthy alcohol use
- Tobacco misuse
- Sexually transmitted infections (STIs) (chlamydia, gonorrhea, and syphilis)
- HIV/AIDS

Unhealthy Alcohol Use

[Box 6-17](#) provides statistics on unhealthy alcohol use.

Box 6-17. Facts about Unhealthy Alcohol Use

- The 2017 NSDUH estimated that more than 140 million Americans aged 12 years and older were current alcohol users based on consumption of alcoholic beverages in the past 30 days.
- 16.7 million were classified as heavy drinkers, and 66.6 million were classified as binge drinkers.²⁴
- An estimated 16 million Americans met the *Diagnostic and Statistical Manual of Mental Disorders, 4th edition (DSM-IV)* definition for alcohol use disorder based on meeting criteria for dependence or abuse.⁴⁴

Alcohol: Screening.

Because early detection of at-risk behaviors may be challenging, the USPSTF recommends screening for risky or hazardous alcohol use and brief behavioral counseling interventions when indicated *for all adults in primary care settings, including pregnant women (grade B)*.⁴⁵

If your patient reports drinking alcoholic beverages, you can begin to assess for unhealthy alcohol use (Box 6-18) by asking some simple screening questions. The Single Alcohol Screening Question (SASQ) asks “*How many times in the past year have you had five or more drinks in a day (men) or four or more drinks in a day (women)*.”⁴⁶ The SASQ has a sensitivity ranging from 0.73 to 0.88 for detecting unhealthy alcohol use with a specificity ranging from 0.74 to 1.00.⁴⁵ The Alcohol Use Disorders Identification Test-Consumption (AUDIT-C) questionnaire asks about how often the person drinks alcohol, how many standard alcohol drinks are consumed on a typical day, and how often the person consumes six or more drinks on one occasion.⁴⁷ The AUDIT-C, which is scored from 0 to 12, has sensitivities ranging from 0.73 to 1.00 using cutoffs of ≥ 3 (women) or ≥ 4 (men). The corresponding specificities range from 0.28 to 0.94.⁴⁵ The widely used CAGE tool, which asks about Cutting down, Annoyance when criticized, Guilty feelings, and Eye-openers, is best at detecting alcohol dependence.⁴⁸

Box 6-18. Unhealthy Alcohol Use

Standard Drink Equivalents: One standard drink is equivalent to 12 oz of regular beer or wine cooler, 8 oz of malt liquor, 5 oz of wine, or 1.5 oz of 80-proof spirits.

Definitions of Drinking Levels for Adults—National Institute of Alcohol Abuse and Alcoholism⁴⁹

	Women	Men
Moderate drinking	≤1 drink/day	≤2 drinks/day
Unsafe drinking levels (increased risk for developing an alcohol use disorder) ^a	>3 drinks/day and >7 drinks/week	>4 drinks/day and >14 drinks/week
Binge drinking ^b	≥4 drinks on one occasion	≥5 drinks on one occasion

^aPregnant women and those with health problems that could be worsened by drinking should not drink any alcohol.

^bBrings blood alcohol level to 0.08%, usually within 2 hrs.

Patients with positive screens for unhealthy alcohol use should be further assessed, including asking about blackouts (loss of memory for events during drinking), seizures, accidents or injuries while drinking, job loss, marital conflict, legal problems, and drinking while driving or operating machinery. Clinicians will need to address the appropriate care strategies for patients with confirmed unhealthy alcohol use.

Alcohol: Counseling.

The USPSTF recently issued a grade B recommendation advising primary care clinicians to provide behavioral counseling interventions to adults with unhealthy alcohol use.⁴⁵ The screening tools described above can be used to identify adults with at-risk or hazardous alcohol use. The USPSTF identified a number of effective behavioral interventions, which varied by elements (feedback, motivational interviewing, drinking diaries, cognitive behavioral therapy, and action plans on alcohol use), delivery method (in person, web based, one on one, group), frequency (most involved at least four sessions), and intensity (most involved ≤2 hours of contact time).⁴⁸

One commonly used approach that has been shown to effectively reduce alcohol use and alcohol-related complications is the Screening, Brief Intervention, and Referral to Treatment (SBIRT) program.^{50,51} This program is designed to be administered in a series of encounters conducted by practitioners who are not experts in substance abuse to reduce and prevent harms for those with nondependent alcohol use. Brief interventions target people at low risk for unhealthy alcohol use by educating them about the

harms of exceeding drinking limits and, if applicable, identifying any links between alcohol use and other health problems. Motivational techniques are used to help those at moderate to high risk for unhealthy alcohol use to reduce their alcohol intake or to seek additional treatment, particularly those with a high-risk screening result. Other government publications also provide useful guidance for counseling and treating patients with unhealthy alcohol use, including the National Institute of Alcohol Abuse and Alcoholism publications, “Helping Patients Who Drink Too Much. A Clinician’s Guide,”⁵² and “Medication for the Treatment of Alcohol Use Disorder: A Brief Guide.”⁵³

Tobacco Use

Box 6-19 provides statistics about tobacco use.

Box 6-19. Facts about Tobacco Use

- Despite declining smoking rates over the past several decades, an estimated 47.4 million (19%) of U.S. adults aged 18 years or older were using tobacco products in 2017, including 41.1 smoking combustible tobacco products.⁵⁴
- The use of tobacco products decreased from 2011–2017 among high school students (24.2% to 19.6%) and among middle school students (7.5% to 5.6%).
- However, e-cigarettes or electronic nicotine delivery systems (ENDS) have become the most frequently used tobacco product among youth, many of whom use two or more tobacco products. Use of these devices is called “*vaping*.”
- Cigarette smoking causes more than 480,000 deaths in the United States each year, nearly one-fifth of all deaths.⁵⁵
- Nonsmokers exposed to smoke have increased risk of lung cancer, ear and respiratory infections, and asthma.

Tobacco: Screening.

The USPSTF has given a grade A recommendation to screening all adults, particularly pregnant women, for tobacco use and providing behavioral interventions and/or pharmacotherapy for tobacco cessation to all who are using tobacco.⁵⁶

Teens are more susceptible to nicotine addiction than adults. While fewer than one out of five high school students smoke, nearly four out of five who do smoke continue into adulthood, even if they plan to quit after a few years.⁵⁷ Smokers are more likely than nonsmokers to develop CVD,

emphysema, and lung cancer. In addition to respiratory tract cancers, smoking can cause cancers of the bladder, cervix, colon and rectum, kidney, oropharynx, larynx, esophagus, stomach, liver, and pancreas as well as acute myeloid leukemia. Half of all long-term smokers die of smoking-related diseases, losing an average of 10 years of life. Smoking is associated with developing diabetes, cataracts, and rheumatoid arthritis and increases risk of infertility, preterm birth, low birth weight, and sudden infant death syndrome.

Questions one may ask at every visit include “*Have you ever used tobacco (smoke, chew, e-cigarettes) or vapor products?*” For nonsmokers, ask about exposure to secondhand smoke and tobacco use by other persons in the household or workplace.

Tobacco: Counseling.

The USPSTF recommends (grade A) that clinicians ask all adult patients about tobacco use, advise tobacco cessation for tobacco users, and then offer behavioral support and pharmacotherapy.⁵⁶ Pregnant women should be similarly screened and advised to stop using tobacco products and be offered behavioral support (grade A). The evidence is insufficient (I statement) to make recommendations about pharmacotherapy for pregnant women. Use the “5 As” framework or the stages of change model to assess readiness to quit using tobacco products (Box 6-20).^{11,56}

See discussion of Transtheoretical or Stages of Change Model on pp. 166–167.

Box 6-20. Assessing Readiness to Quit Smoking: Brief Interventions Models

5 As Model

- **Ask** about tobacco use
- **Advise** to quit
- **Assess** willingness to make a quit attempt
- **Assist** in quit attempt
- **Arrange** follow-up

Transtheoretical or Stages of Change Model

- **Precontemplation**—“I don’t want to quit.”
- **Contemplation**—“I am concerned but not ready to quit now.”
- **Preparation**—“I am ready to quit.”
- **Action**—“I just quit.”
- **Maintenance**—“I quit 6 months ago.”

The most commonly used pharmacotherapies are nicotine replacement therapy (NRT), including patches, gum, lozenges, and inhalers, as well as varenicline, and bupropion SR.⁵⁶ Combining multiple types of NRT has additive benefits and combining pharmacotherapy with behavioral counseling is more effective than either modality alone. Effective behavioral interventions include minimal and intensive individual or group counseling sessions led by clinicians or other types of primary care providers, telephone counseling sessions led by trained professionals (National Smoking Cessation Hotline: 1-800-QUIT-NOW), and tailored, print-based self-help material or self-help tools delivered by apps, web, and mobile interventions (Box 6-21).⁵⁸ Motivational interviewing techniques are also helpful for patients who are not yet ready to quit smoking.⁵⁹ E-cigarettes may benefit adult smokers if used to completely replace the use of all tobacco products, but this remains an active area of research.⁶⁰

Box 6-21. Helpful Clinician Resources

- Centers for Disease Control and Prevention fact sheet on smoking cessation (https://www.cdc.gov/tobacco/data_statistics/fact_sheets/cessation/quitting/index.htm)
- The U.S. Department of Health and Human Services' websites
- BeTobaccoFree (<https://betobaccofree.hhs.gov/quit-now/index.html>)
- SmokeFreeWomen (<https://women.smokefree.gov/pregnancymotherhood>)

Screening and Counseling for STIs

Box 6-22 provides statistics about STIs including human immunodeficiency virus (HIV) and acquired immunodeficiency syndrome (AIDS).

Box 6-22. Facts about Chlamydia, Gonorrhea, Syphilis, and HIV/AIDS^{61–64}

- Of the nearly 2.4 million reported new STI cases in 2017, about 72% were infections from chlamydia, 24% from gonorrhea, and 4% from syphilis (all stages). In recent years, rates of all three infections have been increasing.
- Almost half of these cases occurred in persons between the ages of 15 and 24 years.
- The CDC notes that these figures underestimate the “true national burden” of STIs; many cases of gonorrhea, chlamydia, and syphilis are unreported, and mandatory reporting is not required for infections such as human papilloma virus (HPV), trichomoniasis, and genital herpes.

- In 2017, 38,730 people in the United States were diagnosed with an HIV infection.
- At highest risk are men who have sex with men (MSM) (82% of new infections among males), African Americans (43% of new infections), and Hispanics/Latinos (26% of new infections); injection drug users represent 6% of new HIV infections.
- More than 1.1 million Americans aged ≥ 13 years are currently infected with HIV, although up to 18% remain undiagnosed. An estimated 32.5% of those currently infected with HIV are prescribed antiretroviral therapy (ART), although only about three quarters of them are virally suppressed. Most HIV is being transmitted by HIV-positive persons who are unaware of their status or who are not receiving medical care.
- Nearly 675,000 Americans have died with an AIDS diagnosis.

Chlamydia, Gonorrhea, and Syphilis: Screening.

The USPSTF has given a grade B recommendation for chlamydia and gonorrhea screening in sexually active women aged 24 years and younger; the evidence is insufficient to make a recommendation for sexually active men.⁶⁵ The USPSTF issued a grade A recommendation for screening high-risk nonpregnant adults and adolescents for syphilis infection.⁶⁶ Risk factors included being a MSM, being infected with HIV, and having a history of incarceration or commercial sex work. The USPSTF issued a grade A recommendation for screening all pregnant women for syphilis infection.⁶⁷ The CDC recommends chlamydia and gonorrhea screening annually for all sexually active women aged <25 years and older and women with risk factors such as new or multiple sex partners or a sex partner infected with an STD.⁶⁸ Chlamydia, gonorrhea, and syphilis screening are recommended at least once a year for all sexually active gay, bisexual, and other MSM. MSM who have multiple or anonymous partners should be screened more frequently for STDs (i.e., at 3- to 6-month intervals).

HIV: Screening.

Despite advances in detection and treatment, HIV infection remains a significant public health threat, particularly for younger Americans, MSM, and injection drug users. Identifying early HIV infection and initiating combined ART decreases the risk of progressing to AIDS. Treatment also reduces the risk of transmitting HIV to uninfected heterosexual partners and from a pregnant mother to her child. Current screening recommendations are summarized in [Box 6-23](#).

Box 6-23. Summary: Screening Recommendations for HIV

- The USPSTF gives a grade A recommendation for HIV screening of adolescents and adults from age 15 to 65 years and for screening all pregnant women.⁶⁹ Screening is also recommended for younger adolescents and older adults who are at increased risk for infection.
- The CDC recommends universal HIV testing for adolescents and adults aged 13 to 64 years in healthcare settings and prenatal testing of all pregnant women.⁷⁰
- The CDC recommends an opt-out approach to HIV testing—notifying the patient verbally or in writing that testing will be performed unless the patient declines. Separate written consent is not required.⁷⁰
- Patients and prospective sex partners should be tested before beginning a new sexual relationship.⁷⁰
- One-time testing for low-risk patients is reasonable, but at least annual testing is recommended for high-risk groups, defined as MSM; individuals with multiple sexual partners; past or present injection drug users; persons who exchange sex for money or drugs; and sex partners of persons who are HIV infected, bisexual, or injection drug users. Patients beginning treatment for tuberculosis and those with any STI or requests for STI testing should be tested for coinfection with HIV.⁷⁰

Sexually Transmitted Infections Including HIV: Counseling.

The USPSTF issued a grade B recommendation supporting behavioral counseling for all sexually active adolescents and for adults who are at increased risk for STIs, including HIV/AIDS.⁷¹ Adults at increased risk include those having current or previous STIs, multiple or new sex partners, a sexual partner recently treated for an STI, or sexual contact with sex workers; exchanging sex for money or drugs; currently or formerly using intravenous drugs; and inconsistently or not using condoms outside of a mutually monogamous sexual partnership. The USPSTF noted that behavioral counseling can reduce the risk of acquiring an STI, and successful interventions usually “provide basic information about STIs and STI transmission; assess risk for transmission; and provide training in pertinent skills, such as condom use, communication about safe sex, problem solving, and goal setting.”⁷¹ The CDC recommends using condoms, reducing the number of sex partners, getting vaccinations for hepatitis B and HPV, practicing mutual monogamy, and abstinence.⁷²

Clinicians must master the skills of eliciting the sexual history and asking frank but tactful questions about sexual practices. Key information includes the number of partners in the past month, any history of past STIs, the genders of the patient’s sexual partners, and which body parts they use during sex, so clinicians can base their counseling, STI screening, and prevention

recommendations on sexual behaviors and not identities or assumptions (see also pp. 180–183).

Review the 5Ps of the sexual history in Chapter 3, Health History, p. 96.

For example, when compared to heterosexual patients, women who have sex with women (WSW) are almost 20 times less likely to perceive themselves at risk for STIs but are nearly as likely to have had intercourse, experience twice the rate of pregnancy, and are more likely to have had two or more pregnancies.⁷³

When discussing sexual activity, it is also important to inquire about the nature and patterns of sexual negotiation, such as communication and decision making, and about condom use and STI prevention (pre-exposure prophylaxis [PrEP]). Clinicians should also inquire about the use of toys or other objects for sex.

Patient counseling should be interactive, nonjudgmental, and combine information about general risk reduction with personalized messages based on the patient's personal risk behaviors. As you counsel patients, encourage them to seek prompt attention for any genital lesions or penile discharge. Highlight risky behaviors such as not using condoms, particularly when engaging in anal intercourse; having multiple sexual partners, concomitant use of alcohol and drugs, which may be associated with disinhibition; and engaging in sexual intercourse while being treated for an STI. Ask: *“Have you ever had sex with someone when you didn’t want to?”*, *“Do you use alcohol or any drugs when you have sex?”*, *“Have you exchanged sex for money, drugs, or a place to stay?”* If the patient uses toys or other objects for sex, emphasize the importance of using condoms and appropriately cleaning them if they are sharing the sex toy with others. Ask: *“How do you feel about using condoms?”*, *“In what situations do you feel you need to use condoms?”*, *“Tell me about the last time you had sex and didn’t use a condom.”*

Correct use of male condoms is highly effective in preventing the transmission of HIV, HPV, and other STIs.⁷⁴ Key instructions should include:

- Using a new condom with each sex act.
- Applying the condom before any sexual contact occurs.
- Adding only water-based lubricants.
- Immediately withdraw if the condom breaks during sexual activity and hold the condom during withdrawal to keep it from slipping off.

Standard recommendations for preventing HIV infection include choosing less risky sexual behaviors, getting treated for injection drug use and using sterile equipment, getting HIV tests with partners, and using condoms correctly. Another strategy for preventing HIV infections is PrEP, which involves taking a daily pill containing two antiretroviral drugs (tenofovir and emtricitabine).^{75,76} PrEP is recommended for HIV-negative people who are at risk for HIV through sexual transmission or illicit drug injection. Consistent use has been shown to reduce the risk of HIV infections.

IMMUNIZATION GUIDELINES FOR ADULTS

Immunization guidelines for adults include:

- Influenza vaccine—inactivated (IIV), recombinant (RIV), or live attenuated (LAIV)
- Pneumococcal polysaccharide vaccine (PPSV23) and pneumococcal conjugate vaccine (PCV13)
- Varicella vaccine (VAR)
- Herpes zoster vaccine—recombinant (RZV) or live (ZVL)
- Tetanus, diphtheria (Td) or tetanus, diphtheria, pertussis (Tdap) vaccine
- Human papilloma virus (HPV) vaccine
- Hepatitis A vaccine (HepA)
- Hepatitis B vaccine (HepB)

See discussion for prevention of HPV on pp. 183–188 and in Chapter 21, Female Genitalia, pp. 716–717.

Influenza Vaccine

Provide *flu shots* to everyone aged 6 months or older and especially to those with chronic pulmonary conditions, nursing home residents, household contacts, and healthcare personnel during the flu season including pregnant women during any trimester.

Influenza can cause substantial morbidity and mortality; the influenza season usually begins during the late fall and can last into the spring, peaking between December and February.⁷⁷ The number of annual deaths related to influenza varies depending on the virus type and subtype, ranging in recent years from 12,000 to nearly 80,000 deaths.⁷⁸

The CDC Advisory Committee on Immunization Practices (ACIP) updates its recommendations for vaccination annually (Box 6-24). Two types of vaccine are available.⁷⁹ The “flu shot” is an inactivated vaccine containing killed virus, which comes in a standard dose for those younger than 65 years and a high dose for those ≥ 65 years. A nasal spray vaccine, containing attenuated live viruses, is approved only for healthy people between the ages of 2 and 49 years and is not recommended every year. Because influenza viruses mutate from year to year, each vaccine contains three to four vaccine strains and is modified yearly. Note that annual vaccination is recommended for everyone age ≥ 6 months.

Box 6-24. Summary of 2019 CDC Influenza Vaccine Recommendations—Adults and Children

Annual vaccination is recommended for all people aged 6 months and older, especially the groups listed below⁷⁹:

- Adults and children with chronic pulmonary and cardiovascular conditions (except hypertension) and renal, hepatic, neurologic, hematologic, or metabolic disorders (including diabetes mellitus); persons who are immunosuppressed due to any cause; and persons who are morbidly obese
- Adults ≥ 50 years of age
- Women who are or will be pregnant during influenza season
- Residents of nursing homes and long-term care facilities

- American Indians and Alaska natives
- Healthcare personnel
- Household contacts and caregivers of children ≤ 5 years of age (especially infants \leq age 6 months) and of adults ≥ 50 years of age with clinical conditions placing them at higher risk for complications of influenza

Pneumococcal Vaccine

Recommend *pneumococcal vaccines* to adults 65 years and older, smokers, and those with increased risk of pneumococcal pneumonia between the ages of 19 and 64 years. Two pneumococcal vaccines are recommended. One dose of PCV13 (conjugate vaccine) followed by one dose of PPSV23 (polysaccharide vaccine).

Streptococcal pneumonia causes pneumonia, bacteremia, and meningitis. In 2015, invasive pneumococcal disease accounted for 29,382 cases and 3,254 deaths.⁸⁰ However, the introduction of the 7-valent pneumococcal vaccination for infants and children in 2000 has directly and indirectly (through herd immunity) reduced pneumococcal infections among children and adults.

Since 2010, infants younger than age 2 years have routinely been vaccinated with the 13-valent PCV13. In 2014, the ACIP recommended vaccinating adults aged ≥ 65 years using the PCV13 followed by the 23-valent inactivated PPSV23.⁸¹ The vaccines should not be coadministered. Adults in this age range who never received the PPSV23 should first receive the PCV13 followed 12 months later by the PPSV23.⁸² Adults aged ≥ 65 years previously vaccinated with PPSV23 should receive a dose of PCV13 no earlier than 1 year following the most recent PPSV23 vaccination. The ACIP recommends using PCV13 and PPSV23 for the high-risk groups listed in Box 6-25.

Box 6-25. Pneumococcal Vaccine Recommendations for High-Risk Adults⁸³

Risk Group	Medical Condition	PCV13	PPSV23	
		Recommended	Recommended	Revaccination 5 Years after First Dose
Immunocompetent persons	Chronic heart disease		✓	
	Chronic lung disease		✓	
	Diabetes mellitus		✓	
	Cerebrospinal fluid leak	✓	✓	
	Cochlear implant	✓	✓	
	Alcoholism		✓	
	Chronic liver disease, cirrhosis		✓	
	Cigarette smoking		✓	
Persons with functional or anatomic asplenia	Sickle cell disease	✓	✓	✓
	Congenital or acquired asplenia	✓	✓	✓
Immunocompromised persons	Congenital or acquired immunodeficiency	✓	✓	✓
	HIV infection	✓	✓	✓
	Chronic renal failure	✓	✓	✓
	Nephrotic syndrome	✓	✓	✓
	Leukemia	✓	✓	✓
	Lymphoma	✓	✓	✓
	Hodgkin disease	✓	✓	✓
	Generalized malignancy	✓	✓	✓
	Iatrogenic immunosuppression	✓	✓	✓
	Solid organ transplants	✓	✓	✓
	Multiple myeloma	✓	✓	✓

Varicella Vaccine

Recommend VAR to adults born in the United States in 1980 or later who have not received two doses of chickenpox vaccine or never had chickenpox.

Varicella infection, or *chicken pox*, usually occurs in childhood and causes an itchy rash. Infections can also occur in adults, particularly immunocompromised patients who are at risk for disseminated disease. Before the varicella vaccination program was implemented in the United States in 2006, an estimated 4 million cases occurred each year.⁸⁴ By 2014, the annual incidence of varicella had declined by nearly 85%.

A two-dose series of varicella vaccine is recommended for children under age 13 and those aged 13 and older who were previously unvaccinated and who have no evidence of immunity. Live vaccines should not be given to pregnant women or people who have a very weakened immune system, which includes people with HIV infection and a CD4 count less than 200.⁸⁵

Herpes Zoster Vaccine

Offer RZV vaccine (two doses, 2 to 6 months apart) to adults 50 years and older, including adults who have had shingles or received the previous shingles vaccine.

Herpes zoster, which results from reactivation of latent varicella (chicken pox) virus infection within the sensory ganglia, usually causes painful unilateral vesicular rashes in a dermatomal distribution.⁸⁶ The lifetime risk of herpes zoster infection is about one in three, and is higher for women than for men. Up to one in four adults experience complications following infection, including postherpetic neuralgia (persistent pain in the area of the rash), bacterial skin infections, ophthalmic complications, cranial and peripheral neuropathies, encephalitis, pneumonitis, and hepatitis. Herpes zoster risk is increased in immunocompromised conditions including cancer, HIV, bone marrow or organ transplantation, and immunosuppressive therapies. Increasing age is also strongly associated with developing both herpes zoster infection and postherpetic neuralgia.

The herpes zoster vaccine effectively reduces the short-term risks for zoster and postherpetic neuralgia in adults ≥ 50 years.^{87,88} The ACIP currently recommends offering the two-dose series of RZV for immunocompetent adults aged ≥ 50 years.⁸⁹ Doses should be 2 to 6 months apart.

Tetanus, Diphtheria, Pertussis Vaccine

Recommend once, regardless of last Td vaccine. Offer the Td vaccine booster every 10 years. Pregnant women also need Tdap vaccine during every pregnancy.

About 30 cases of tetanus are reported each year in the United States. The infection is caused by the anaerobic bacterium *Clostridia tetani*, which

enters the body through broken skin.⁹⁰ Tetanus or “lockjaw” is a neurologic disorder that causes intense painful muscle contractions that can affect swallowing and breathing. Diphtheria is caused by *Corynebacterium diphtheriae* and is usually spread through respiratory droplets.⁹¹ The infection causes a “pseudomembrane” of dead respiratory tissue that can extend throughout the respiratory tract. Complications can include pneumonia, myocarditis, neurologic toxicities, and kidney failure. However, only two cases were reported in the United States between 2004 and 2017. Pertussis, or “whooping cough,” is a contagious respiratory disease caused by *Bordetella pertussis*. In 2012, the CDC reported over 48,000 cases.⁹² Vaccination has dramatically reduced the number of cases of these diseases.

All adults aged 19 and older who have not previously received a Tdap vaccine should receive one dose followed by a Td booster every 10 years.⁸⁵

Human Papillomavirus Vaccine

Recommend HPV vaccination for females and males starting at age 11 or 12 years (as early as age 9 years); females age 13 through 26 years and for males age 13 through 21 years who have not been vaccinated previously or who have not completed the vaccination series; and MSM ages 22 through 26 or men who are immunocompromised.

See discussion of HPV in women in Chapter 21, Female Genitalia, pp. 716–717.

HPV is the most common STI in the United States. Approximately half of new infections occur among persons aged 15 through 24 years.⁹³ HPV is associated with cervical, vulvar, and vaginal cancer in females; penile cancer in males; and anal and oropharyngeal cancer in both women and men.⁹⁴

ACIP recommends vaccinating all adolescents at ages 11 or 12 (though vaccination can begin at age 9) with the 9-valent HPV vaccine. Depending on age at initial vaccination, either a two-dose (ages 9 through 14) or three-dose (ages 15 and older) series will be administered within a period of 6 to 12 months. A three-dose series is recommended for those who are immunocompromised or have a history of sexual abuse or assault.⁹⁵

Guidelines recommend giving HPV vaccination to adults through age 26⁹⁶; however, the U.S. Food and Drug Administration recently approved using the 9-valent vaccine for men and women ages 27 through 45.⁹⁷

For men, the vaccine can prevent HPV-related diseases (genital warts, anal cancer, and penile cancer), lower the risk of oropharyngeal cancers, and possibly reduce HPV transmission to female sexual partners.⁹⁷

HPV vaccine benefits for women are discussed in Chapter 21, Female Genitalia, pp. 716–717.

Hepatitis A Vaccine

Recommend a two-dose series for those at risk for hepatitis A infection including those with chronic liver disease or clotting factor disorders; MSM; injection or noninjection drug users; and people who are homeless, travel in countries with high or intermediate endemic hepatitis A, and who have close personal contact with international adoptee with high or intermediate endemic hepatitis A. Persons not at risk but wanting protection from hepatitis A infection should also receive the full two-dose series.

See discussion of viral hepatitis A in Chapter 19, Abdomen, pp. 649–650.

Hepatitis B Vaccine

Recommend a two- or three-dose series for those at risk for hepatitis B infection including those with hepatitis C virus infection, chronic liver disease, HIV infection, sexual exposure risk, current or recent injection drug use, or percutaneous or mucosal risk for exposure to blood and persons who are incarcerated or travel in countries with high or intermediate endemic hepatitis B. Persons not at risk but wanting protection from hepatitis B infection should also receive the full two- or three-dose series.

See discussion of viral hepatitis B in Chapter 19, Abdomen, p. 650.

PREVENTIVE CARE IN SPECIAL POPULATIONS

Screening, counseling, and immunization recommendations for children, older adults, and pregnant women are found in Unit 3, Special Populations.

DISEASE-SPECIFIC RECOMMENDATIONS

To provide appropriate context, the screening and prevention recommendations for various diseases and conditions, are discussed in the individual regional examination chapters.

REFERENCES

1. Potvin L, Jones CM. Twenty-five years after the Ottawa Charter: the critical role of health promotion for public health. *Can J Public Health*. 2011;102(4):244–248.
2. U.S. Preventive Services Task Force. <https://www.uspreventiveservicestaskforce.org/>. Published 2019. Accessed April 7, 2019.
3. Institute of Medicine of the National Academies. Clinical Practice Guidelines We Can Trust. 2011. <http://www.nationalacademies.org/hmd/~/media/Files/Report%20Files/2011/Clinical-Practice-Guidelines-We-Can-Trust/Clinical%20Practice%20Guidelines%202011%20Insert.pdf>. Accessed May 5, 2019.
4. U.S. Preventive Services Task Force. Grade Definitions. U.S. Department of Health & Human Services. <http://www.uspreventiveservicestaskforce.org/uspstf/grades.htm>. Published 2018. Accessed April 7, 2019.
5. Guyatt GH, Oxman AD, Vist GE, et al. GRADE: an emerging consensus on rating quality of evidence and strength of recommendations. *BMJ*. 2008;336(7650):924–926.
6. Wilson JMG, Jungner G. *Principles and Practices of Screening for Disease*. Geneva: World Health Organization; 1968.
7. Harris R, Sawaya GF, Moyer VA, et al. Reconsidering the criteria for evaluating proposed screening programs: reflections from 4 current and former members of the U.S. Preventive services task force. *Epidemiol Rev*. 2011;33:20–35.
8. Andermann A, Blancquaert I, Beauchamp S, et al. Revisiting Wilson and Jungner in the genomic age: a review of screening criteria over the past 40 years. *Bull World Health Organ*. 2008;86(4):317–319.
9. Armstrong K, Moye E, Williams S, et al. Screening mammography in women 40 to 49 years of age: a systematic review for the American College of Physicians. *Ann Intern Med*. 2007;146(7):516–

10. Prochaska JO, DiClemente CC. Stages and processes of self-change of smoking: toward an integrative model of change. *J Consult Clin Psychol*. 1983;51(3):390–395.
11. Norcross JC, Prochaska JO. Using the stages of change. *Harv Ment Health Lett*. 2002;18(11):5–7.
12. Prochaska JO. Staging: a revolution in helping people change. *Manag Care*. 2003;12(9 Suppl):6–9.
13. Hashemzadeh M, Rahimi A, Zare-Farashbandi F, et al. Transtheoretical model of health behavioral change: a systematic review. *Iran J Nurs Midwifery Res*. 2019;24(2):83–90.
14. Prochaska JO, Velicer WF. The transtheoretical model of health behavior change. *Am J Health Promot*. 1997;12(1):38–48.
15. Miller WR, Rollnick S. *Motivational Interviewing*. 3rd ed. New York: The Guilford Press; 2013.
16. Miller WR, Rollnick S. *Motivational Interviewing: Helping People Change*. The Guilford Press; 2012.
17. Rollnick S, Butler CC, Kinnnersley P, et al. Motivational interviewing. *BMJ*. 2010;340:c1900.
18. Public Health Agency of Canada. Canadian Immunization Guide. <https://www.canada.ca/en/public-health/services/canadian-immunization-guide.html>. Published 2018. Updated January 28, 2018. Accessed May 3, 2019.
19. Centers for Disease Control and Prevention. General Best Practice Guidelines for Immunization: Best Practices Guidance of the Advisory Committee on Immunization Practices (ACIP). <https://www.cdc.gov/vaccines/hcp/acip-recs/general-recs/glossary.html>. Published 2017. Updated July 12, 2017. Accessed May 2, 2019.
20. Nicolas CI, Mary LP, Lindsey RB. Immunizations. In: Singh AK, Loscalzo J, eds. *The Brigham Intensive Review of Internal Medicine*. 2nd ed. Oxford, UK: 2014.
21. Centers for Disease Control and Prevention, About Adult BMI. https://www.cdc.gov/healthyweight/assessing/bmi/adult_bmi/index.html. Published 2017. Accessed April 25, 2019.
22. Centers for Disease Control and Prevention. Defining Adult Overweight and Obesity. <https://www.cdc.gov/obesity/adult/defining.html>. Accessed April 25, 2019.
23. Siu AL; U.S. Preventive Services Task Force. Screening for abnormal blood glucose and type 2 diabetes mellitus: U.S. Preventive Services Task Force recommendation statement. *Ann Intern Med*. 2015;163(11):861–868.
24. Substance Abuse and Mental Health Services Administration, Center for Behavioral Health Statistics and Quality. *Key Substance Abuse and Mental Health Indicators in the United States: Results from the 2017 National Survey on Drug Use and Health*. Rockville, MD: Center for Behavioral Health Statistics and Quality, Substance Abuse and Mental Health Services Administration; 2018.
25. Centers for Disease Control and Prevention. Opioid Overdose: Understanding the Epidemic. <https://www.cdc.gov/drugoverdose/epidemic/index.html>. Published 2018. Accessed April 12, 2019.
26. American Psychiatric Association. *Diagnostic and Statistical Manual of Mental Disorders*. 4th ed. Washington, DC: 2000.
27. Strazzullo P, D’Elia L, Kandala NB, et al. Salt intake, stroke, and cardiovascular disease: meta-analysis of prospective studies. *BMJ*. 2009;339:b4567.

28. Smith PC, Schmidt SM, Allensworth-Davies D, et al. A single-question screening test for drug use in primary care. *Arch Intern Med*. 2010;170(13):1155–1160.
29. Smith SG, Zhang X, Basile KC, et al. *The National Intimate Partner and Sexual Violence Survey (NISVS): 2015 Data Brief-Updated Release*. Atlanta, GA: National Center for Injury Prevention and Control, Centers for Disease Control and Prevention; 2018.
<https://www.cdc.gov/violenceprevention/pdf/2015data-brief508.pdf>. Accessed May 4, 2019.
30. Petrosky E, Blair JM, Betz CJ, et al. Racial and ethnic differences in homicides of adult women and the role of intimate partner violence—United States, 2003–2014. *MMWR Morb Mortal Wkly Rep*. 2017;66(28):741–746.
31. Acierno R, Hernandez MA, Amstadter AB, et al. Prevalence and correlates of emotional, physical, sexual, and financial abuse and potential neglect in the United States: the National Elder Mistreatment Study. *Am J Public Health*. 2010;100(2):292–297.
32. U.S. Preventive Services Task Force; Curry SJ, Krist AH, et al. Screening for intimate partner violence, elder abuse, and abuse of vulnerable adults: US Preventive Services Task Force Final recommendation statement. *JAMA*. 2018;320(16):1678–1687.
33. Hall J. *Elder Abuse Surveillance: Uniform Definitions and Recommended Core Data Elements. Version 1.0*. Atlanta, Georgia: Centers for Disease Control and Prevention, National Center for Injury Prevention and Control, Division of Violence Prevention; 2016.
34. Alpert EJ. Addressing domestic violence: the (long) road ahead. *Ann Intern Med*. 2007;147:666–667.
35. World Health Organization. Responding to intimate partner violence and sexual violence against women. *WHO clinical and policy guidelines*. 2013.
36. U.S. Preventive Services Task Force; Curry SJ, Krist AH, et al. Behavioral weight loss interventions to prevent obesity-related morbidity and mortality in adults: US Preventive Services Task Force recommendation statement. *JAMA*. 2018;320(11):1163–1171.
37. U.S. Department of Health and Human Services. *Managing Overweight and Obesity in Adults*. National Heart, Lung, and Blood Institute; 2013.
<https://www.nhlbi.nih.gov/sites/default/files/media/docs/obesity-evidence-review.pdf>. Accessed May 4, 2019.
38. LeBlanc ES, Patnode CD, Webber EM, et al. Behavioral and pharmacotherapy weight loss interventions to prevent obesity-related morbidity and mortality in adults: updated evidence report and systematic review for the US Preventive Services Task Force. *JAMA*. 2018;320(11):1172–1191.
39. United States Department of Agriculture. Dietary Guidelines for Americans. 2015–2020.
https://health.gov/dietaryguidelines/2015/resources/2015-2020_Dietary_Guidelines.pdf. Published 2015. Accessed April 30, 2019.
40. United States Department of Agriculture. 10 Tips: Choose MyPlate.
<https://www.choosemyplate.gov/ten-tips-choose-myplate>. Published 2017. Accessed April 30, 2019.
41. U.S. Department of Health and Human Services. *Physical Activity Guidelines for Americans*. 2nd ed. Washington, DC; 2018. https://health.gov/paguidelines/second-edition/pdf/Physical_Activity_Guidelines_2nd_edition.pdf. Accessed May 4, 2019.
42. Benjamin EJ, Virani SS, Callaway CW, et al. Heart Disease and Stroke Statistics—2018 Update: A Report From the American Heart Association. *Circulation*. 2018;137(12):e67–e492.

43. U.S. Preventive Services Task Force; Grossman DC, Bibbins-Domingo K, et al. Behavioral counseling to promote a healthful diet and physical activity for cardiovascular disease prevention in adults without cardiovascular risk factors: US Preventive Services Task Force recommendation statement. *JAMA*. 2017;318(2):167–174.
44. American Psychiatric Association. *Diagnostic and Statistical Manual of Mental Disorders (DSM-5)*. 5th ed. Arlington, VA: American Psychiatric Publishing; 2013.
45. U.S. Preventive Services Task Force; Curry SJ, Krist AH, et al. Screening and behavioral counseling interventions to reduce unhealthy alcohol use in adolescents and adults: US Preventive Services Task Force recommendation statement. *JAMA*. 2018;320(18):1899–1909.
46. Smith PC, Schmidt SM, Allensworth-Davies D, et al. Primary care validation of a single-question alcohol screening test. *J Gen Intern Med*. 2009;24(7):783–788.
47. Bush K, Kivlahan DR, McDonell MB, et al. The AUDIT alcohol consumption questions (AUDIT-C): an effective brief screening test for problem drinking. Ambulatory Care Quality Improvement Project (ACQUIP). Alcohol use disorders identification test. *Arch Intern Med*. 1998;158(16):1789–1795.
48. O'Connor EA, Perdue LA, Senger CA, et al. Screening and behavioral counseling interventions to reduce unhealthy alcohol use in adolescents and adults: updated evidence report and systematic review for the US Preventive Services Task Force. *JAMA*. 2018;320(18):1910–1928.
49. National Institute on Alcohol Abuse and Alcoholism (NIAAA). Helping Patients Who Drink Too Much: A Clinician's Guide. <https://www.niaaa.nih.gov/guide>. Published 2005. Accessed April 11, 2019.
50. American Public Health Association and Education Development Center I. Alcohol Screening and Brief Intervention. A guide for public health practitioners. National Highway Traffic Safety Administration, US Department of Transportation. https://www.integration.samhsa.gov/clinical-practice/alcohol_screening_and_brief_interventions_a_guide_for_public_health_practitioners.pdf. Published 2008. Accessed April 26, 2019.
51. Substance Abuse and Mental Health Services Administration. SBIRT: Screening, Brief Intervention, and Referral to Treatment. US Department of Health and Human Services Health Resources and Services Administration. <https://www.integration.samhsa.gov/clinical-practice/sbirt>. Accessed April 27, 2019.
52. National Institute on Alcohol Abuse and Alcoholism (NIAAA). *Helping Patients Who Drink Too Much. A Clinician's Guide*: US Department of Health and Human Services; 2016. <https://www.niaaa.nih.gov/sites/default/files/publications/guide.pdf>. Accessed May 4, 2019.
53. National Institute on Alcohol Abuse and Alcoholism (NIAAA). *Medication for the Treatment of Alcohol Use Disorder: A Brief Guide*. Rockville, MD: Substance Abuse and Mental Health Services Administration and National Institute on Alcohol Abuse and Alcoholism; 2015.
54. Wang TW, Asman K, Gentzke AS, et al. Tobacco Product Use Among Adults—United States, 2017. *MMWR Morb Mortal Wkly Rep*. 2018;67(44):1225–1232.
55. Centers for Disease Control and Prevention. Health Effects of Cigarette Smoking. https://www.cdc.gov/tobacco/data_statistics/fact_sheets/health_effects/effects_cig_smoking/index.htm. Published 2018. Accessed April 12, 2019.
56. Siu AL; U.S. Preventive Services Task Force. Behavioral and pharmacotherapy interventions for tobacco smoking cessation in adults, including pregnant women: U.S. Preventive Services Task

Force recommendation statement. *Ann Intern Med.* 2015;163(8):622–634.

57. Talking to Teens About Tobacco Use. Preventing Tobacco Use Among Youth and Young Adults: A Report of the Surgeon General Web site.
http://www.cdc.gov/tobacco/data_statistics/sgr/2012/pdfs/physician_card508.pdf. Published 2012. Accessed April 21, 2019.
58. Patel MS, Steinberg MB. In the Clinic. Smoking cessation. *Ann Intern Med.* 2016;164(5):ITC33–ITC48.
59. Rigotti NA. Strategies to help a smoker who is struggling to quit. *JAMA.* 2012;308(15):1573–1580.
60. Centers for Disease Control and Prevention. Electronic cigarettes. What’s the bottom line?
https://www.cdc.gov/tobacco/basic_information/e-cigarettes/pdfs/Electronic-Cigarettes-Infographic-p.pdf. Published 2019. Accessed April 21, 2019.
61. Centers for Disease Control and Prevention. *Sexually Transmitted Disease Surveillance, 2017*. Atlanta, GA: U.S. Department of Health and Human Services; 2018.
https://www.cdc.gov/std/stats17/2017-STD-Surveillance-Report_CDC-clearance-9.10.18.pdf. Accessed February 29, 2020.
62. Centers for Disease Control and Prevention. HIV in the United States and Dependent Areas.
<https://www.cdc.gov/hiv/statistics/overview/ata glance.html>. Published 2019. Accessed April 12, 2019.
63. Skarbinski J, Rosenberg E, Paz-Bailey G, et al. Human immunodeficiency virus transmission at each step of the care continuum in the United States. *JAMA Intern Med.* 2015;175(4):588–596.
64. Centers for Disease Control and Prevention. CDC Fact Sheet. Today’s HIV/AIDS Epidemic.
<https://www.cdc.gov/nchhstp/newsroom/docs/factsheets/todaysepidemic-508.pdf>. Published 2016. Accessed April 12, 2019.
65. LeFevre ML; U.S. Preventive Services Task Force, Screening for Chlamydia and gonorrhea: U.S. Preventive Services Task Force recommendation statement. *Ann Intern Med.* 2014;161(12):902–910.
66. U.S. Preventive Services Task Force; Bibbins-Domingo K, Grossman DC, et al. Screening for syphilis infection in nonpregnant adults and adolescents: US Preventive Services Task Force recommendation statement. *JAMA.* 2016;315(21):2321–2327.
67. U.S. Preventive Services Task Force; Curry SJ, Krist AH, et al. Screening for syphilis infection in pregnant women: US Preventive Services Task Force Reaffirmation recommendation statement. *JAMA.* 2018;320(9):911–917.
68. Centers for Disease Control and Prevention. Screening Recommendations and Considerations Referenced in Treatment Guidelines and Original Sources.
<https://www.cdc.gov/std/tg2015/screening-recommendations.htm>. Published 2015. Accessed April 12, 2019.
69. Moyer VA; U.S. Preventive Services Task Force, Screening for HIV: U.S. Preventive Services Task Force recommendation statement. *Ann Intern Med.* 2013;159(1):51–60.
70. Branson BM, Handsfield HH, Lampe MA, et al. Revised recommendations for HIV testing of adults, adolescents, and pregnant women in health-care settings. *MMWR Recomm Rep.* 2006;55(RR-14):1–17; quiz CE11–14.
71. LeFevre ML; U.S. Preventive Services Task Force. Behavioral counseling interventions to prevent sexually transmitted infections: U.S. Preventive Services Task Force recommendation statement.

Ann Intern Med. 2014;161(12):894–901.

72. Centers for Disease Control and Prevention. How you can prevent sexually transmitted diseases. <https://www.cdc.gov/std/prevention/default.htm>. Published 2016. Accessed April 30, 2019.
73. Saewyc EM, Bearinger LH, Blum RW, et al. Sexual intercourse, abuse and pregnancy among adolescent women: does sexual orientation make a difference? *Fam Plann Perspect.* 1999;31(3):127–131.
74. Centers for Disease Control and Prevention. Condom Fact Sheet in Brief. <https://www.cdc.gov/condomeffectiveness/brief.html>. Published 2103. Accessed April 30, 2019.
75. Centers for Disease Control and Prevention. Pre-exposure Prophylaxis (PrEP) for HIV prevention. <https://www.cdc.gov/hiv/pdf/library/factsheets/pre-exposure-prophylaxis-hiv-prevention.pdf>. Published 2014. Accessed April 16, 2019.
76. Centers for Disease Control and Prevention. *Preexposure prophylaxis for the prevention of HIV infection in the United States—2017 Update: a clinical practice guideline.* 2018, US Public Health Service. <https://www.cdc.gov/hiv/pdf/library/factsheets/pre-exposure-prophylaxis-hiv-prevention.pdf>. Accessed May 4, 2019.
77. Centers for Disease Control and Prevention. The flu season. US Department of Health and Human Services. <https://www.cdc.gov/flu/about/season/flu-season.htm>. Published 2015. Accessed April 7, 2019.
78. Centers for Disease Control and Prevention. Past Seasons Estimated Influenza Disease Burden. US Department of Health and Human Services. <https://www.cdc.gov/flu/about/burden/past-seasons.html>. Published 2018. Accessed April 7, 2019.
79. Grohskopf LA, Sokolow LZ, Broder KR, et al. Prevention and control of seasonal influenza with vaccines: recommendations of the Advisory Committee on Immunization Practices—United States, 2018–19 influenza season. *MMWR Recomm Rep.* 2018;67(3):1–20.
80. Gierke R, McGee L, Beall B, et al. Pneumococcal. In: Roush SW, Baldy LM, Hall MAK, eds. *Manual for the Surveillance of Vaccine-Preventable Diseases.* Atlanta, GA: Centers for Disease Control and Prevention, Department of Health and Human Services; 2018.
81. Tomczyk S, Bennett NM, Stoecker C, et al. Use of 13-valent pneumococcal conjugate vaccine and 23-valent pneumococcal polysaccharide vaccine among adults aged ≥ 65 years: recommendations of the Advisory Committee on Immunization Practices (ACIP). *MMWR Morb Mortal Wkly Rep.* 2014;63(37):822–825.
82. Kobayashi M, Bennett NM, Gierke R, et al. Intervals between PCV13 and PPSV23 vaccines: recommendations of the Advisory Committee on Immunization Practices (ACIP). *MMWR Morb Mortal Wkly Rep.* 2015;64(34):944–947.
83. Centers for Disease Control and Prevention (CDC). Use of 13-valent pneumococcal conjugate vaccine and 23-valent pneumococcal polysaccharide vaccine for adults with immunocompromising conditions: recommendations of the Advisory Committee on Immunization Practices (ACIP). *MMWR Morb Mortal Wkly Rep.* 2012;61(40):816–819.
84. Lopez AS, Zhang J, Marin M. Epidemiology of varicella during the 2-dose varicella vaccination program—United States, 2005–2014. *MMWR Morb Mortal Wkly Rep.* 2016;65(34):902–905.
85. Centers for Disease Control and Prevention. Recommended adult immunization schedule for ages 19 years or older, United States, 2019. <https://www.cdc.gov/vaccines/schedules/hcp/imz/adult.html>. Published 2019. Accessed April 2, 2019.

86. Centers for Disease Control and Prevention. Shingles (Herpes Zoster). US Department of Health and Human Services. <https://www.cdc.gov/shingles/hcp/clinical-overview.html>. Published 2017. Accessed April 7, 2019.
87. Lal H, Cunningham AL, Godeaux O, et al. Efficacy of an adjuvanted herpes zoster subunit vaccine in older adults. *N Engl J Med*. 2015;372(22):2087–2096.
88. Cunningham AL, Lal H, Kovac M, et al. Efficacy of the herpes zoster subunit vaccine in adults 70 years of age or older. *N Engl J Med*. 2016;375(11):1019–1032.
89. Dooling KL, Guo A, Patel M, et al. Recommendations of the Advisory Committee on Immunization practices for use of Herpes Zoster vaccines. *MMWR Morb Mortal Wkly Rep*. 2018;67(3):103–108.
90. Centers for Disease Control and Prevention. Tetanus. <https://www.cdc.gov/tetanus/index.html>. Published 2019. Accessed April 8, 2019.
91. Centers for Disease Control and Prevention. Diphtheria. <https://www.cdc.gov/diphtheria/>. Published 2018. Accessed April 8, 2019.
92. Centers for Disease Control and Prevention. Pertussis (Whooping Cough). <https://www.cdc.gov/pertussis/clinical/index.html>. Published 2017. Accessed April 8, 2019.
93. Van Dyne EA, Henley SJ, Saraiya M, et al. Trends in human papillomavirus-associated cancers—United States, 1999–2015. *MMWR Morb Mortal Wkly Rep*. 2018;67(33):918–924.
94. Human Papillomavirus (HPV). Immunization Action Coalition (IAC). http://www.immunize.org/askexperts/experts_hpv.asp#vaccine. Updated March 28, 2019. Accessed April 21, 2019.
95. Centers for Disease Control and Prevention. Recommended Child and Adolescent Immunization Schedule for ages 18 years or younger, United States, 2019. <https://www.cdc.gov/vaccines/schedules/hcp/imz/child-adolescent.html>. Published 2019. Accessed April 9, 2019.
96. Kim DK, Hunter P. Advisory Committee on Immunization Practices Recommended Immunization schedule for adults aged 19 years or older—United States, 2019. *MMWR Morb Mortal Wkly Rep*. 2019;68(5):115–118.
97. U.S. Food and Drug Administration. *FDA approves extended use of Gardasil 9 to include individuals 27 through 45 years old*. 2018, U.S. Department of Health and Human Services. [cited 2019 May 4] Available at <https://www.fda.gov/NewsEvents/Newsroom/PressAnnouncements/ucm622715.htm>.

CHAPTER 7

Evaluating Clinical Evidence

The Bates' suite offers these additional resources to enhance learning and facilitate understanding of this chapter:

- *Bates' Pocket Guide to Physical Examination and History Taking*, 9th edition
- *Bates' Visual Guide to Physical Examination* (All Volumes)
- thePoint online resources, for students and instructors:
<http://thepoint.lww.com>

Clinical decision making requires integrating clinical expertise, patient preferences, and the best available clinical evidence (Fig. 7-1).¹ Acquisition of corresponding skills for each of these components is essential for excellence in patient care. You will develop your clinical expertise as you practice your clinical discipline, enabling you to more efficiently make diagnoses and identify potential interventions. You will also begin to learn how to incorporate your patients' individualized preferences, concerns, and expectations into those health decisions. Finally, you will learn to select the current best evidence from the full spectrum of studies available as the basis of your assessments and recommendations.² Throughout the regional examination chapters, you will encounter current evidence for using elements of the history and physical examination to support diagnostic reasoning. This chapter provides you with foundational knowledge about the criteria for evaluating that clinical evidence.

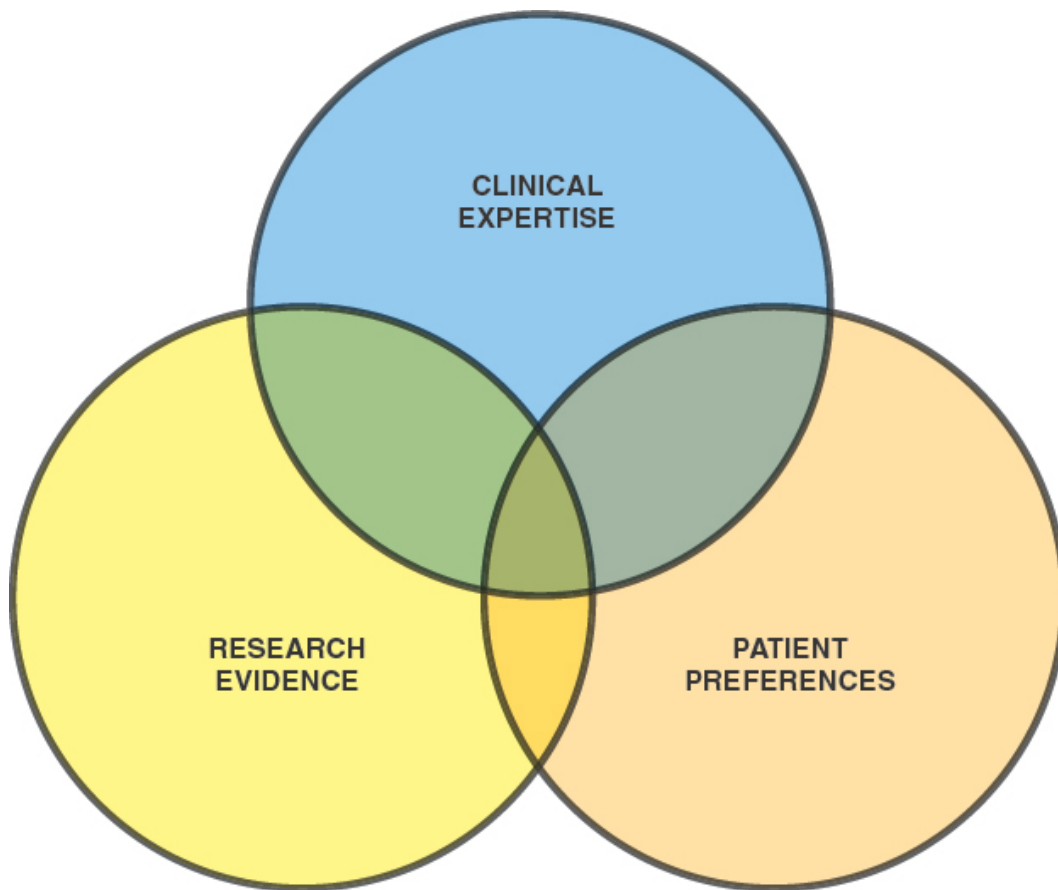

FIGURE 7-1. Evidence-based clinical practice Venn diagram. (Adapted from Haynes RB et al. *ACP J Club*. 1996;125(3):A14–A16.)

Chapter Content Guide

- Using Elements of the History and Physical Examination as Diagnostic Tests
- Evaluating Diagnostic Tests
- Applying Concepts to Screening Tests
- Critically Appraising Clinical Evidence
- Communicating Clinical Evidence to Patients

USING ELEMENTS OF THE HISTORY AND PHYSICAL EXAMINATION AS

DIAGNOSTIC TESTS

As discussed in [Chapter 5](#), the process of diagnostic reasoning begins with the generation of a list of potential causes for the patient's problems (*differential diagnosis*). As you learn more about your patient, you will assign probabilities to various diagnoses that correspond to how likely they are to explain your patient's problem with the goal of determining the need to perform additional testing or initiate treatment.³

See [Chapter 5, Clinical Reasoning, Assessment, and Plan](#), for discussion of probability of diagnosis, pp. 154–156.

Key elements from the history, especially those discussed in the History of Present Illness (e.g., precordial chest pain, a vertiginous sensation, or orthopnea), are used in this initial step in the diagnostic reasoning process. This is also true for findings in the physical examination elicited through the classic techniques of inspection, palpation, percussion, and auscultation or through special maneuvers.

[Box 7-1](#) illustrates how selected elements in the history and physical examination might be used to support diagnostic reasoning.

Box 7-1. Example Use of History and Physical Examination Findings to Support Diagnostic Reasoning

The patient is a 43-year-old female who presents with an acute episode of right upper quadrant abdominal pain. The pain is steady and severe, has lasted for over 4 hours, and developed about an hour after eating a fatty meal. She reports nausea, vomiting, and anorexia.

Studies evaluating the predictive value of elements of the history suggest that the location of this patient's pain and her symptoms—often preceded by a fatty meal—increase the likelihood of this being cholecystitis.^{4,5} However, your list of possible causes also includes diagnoses such as biliary colic, acute cholangitis, or hepatitis.

On physical examination, she has a temperature of 38°C, her blood pressure is 145/90 mm Hg, her pulse is 110 per minute, and she appears uncomfortable. She is not jaundiced but has right upper quadrant tenderness without rebound and a positive Murphy sign (suggestive of inflammatory irritation of the gallbladder).⁶

The presence or absence of jaundice and rebound tenderness has not been consistently found to be significantly associated with acute cholecystitis.^{4,5} However, fever, right upper quadrant tenderness, and positive Murphy sign increase the likelihood of acute cholecystitis. Nonetheless, you still need to consider the other diagnoses in your list.

Laboratory studies show an elevated white blood cell count and normal liver function tests, including transaminases, bilirubin, and alkaline phosphatase.

These results make the diagnosis of acute hepatitis unlikely, though they do not substantially alter the likelihood of having acute cholecystitis. Indeed, no single element of the history, physical examination, or laboratory results is sufficient to help you cross the treatment threshold for acute cholecystitis. Because the suspicion for a gallbladder problem is high, the next step in this case is visually confirming abnormalities of the gallbladder with imaging.

The right upper quadrant bedside ultrasound shows gallstones and gallbladder wall thickening. The sonographic Murphy sign is positive. These results confirm the diagnosis of acute cholecystitis and the patient will be admitted for antibiotics and surgery.

See Chapter 19, Abdomen, for discussion of the Murphy sign and its use in assessing a tender abdomen, p. 648.

EVALUATING DIAGNOSTIC TESTS

You can turn to the clinical literature to determine *quantitatively* how a diagnostic test—any information in the clinical history and physical examination, as well as laboratory tests, radiographic imaging, and procedures—has the ability to revise the probabilities of the possible causes for a patient’s condition (*differential diagnosis*). Two concepts in evaluating diagnostic tests will be explored: the *validity* of the findings and the *reproducibility* of the test results.

Validity

The initial step in evaluating a diagnostic test is to determine whether it provides valid results. *Does the test accurately identify whether a patient has a disease?* This involves comparing the test against a *gold standard*—the best measure of whether a patient has a disease. This could be a biopsy to evaluate a lung nodule, a structured psychiatric examination by an expert to evaluate a patient for depression, or a colonoscopy to evaluate a patient with a positive stool blood test.

The 2×2 table is the basic format for evaluating the performance characteristics of a diagnostic test, which means how much the test results revise probabilities for disease (Box 7-2). The two columns represent patients with disease present and patients with disease absent, respectively.

These categorizations are based on the gold-standard test. The two rows correspond to the presence of the element of the history or physical examination of interest (positive) or its absence (negative). The four cells (a, b, c, d) would then correspond to true positives, false positives, false negatives, and true negatives, respectively.⁷

Box 7-2. Setting up the 2 × 2 Table

History Element	or	PE	Gold Standard: Disease Present	Gold Standard: Disease Absent
Present (test positive)			a True positive	b False positive
Absent (test negative)			c False negative	d True negative

Sensitivity and Specificity.

The first test statistics to estimate are *sensitivity* and *specificity* (Box 7-3).

Box 7-3. Sensitivity and Specificity

- **Sensitivity** is the probability that a person with disease has a positive test. This is represented as $a/(a + c)$ in the disease present column of the 2 × 2 table.
Sensitivity is also known as the true positive rate.
- **Specificity** is the probability that a nondiseased person has a negative test, represented as $d/(b + d)$ in the disease absent column of the 2 × 2 table.
Specificity is also known as the true negative rate.

Knowing the sensitivity and specificity of a test does not necessarily help you make clinical decisions because they are statistics based on knowing whether the patient has disease. However, there are two exceptions. A negative result from a test with a high sensitivity (i.e., a very low false-negative rate) usually excludes disease. This is represented by the mnemonic **SnNOUT**—a **S**ensitive test with a **N**egative result rules **OUT** disease. Conversely, a positive result in a test with high specificity (e.g., a very low-false-positive rate) usually indicates disease. This is represented by the mnemonic **SpPIN**—a **S**pecific test with a **P**ositive result rules **IN** disease.⁸

For example, if you suspect that the likely cause of a patient's low back pain is a herniated lumbosacral disc, you may want to perform physical examination maneuvers that could assist in bolstering your diagnosis. One maneuver, called the *straight-leg raise test*, has a sensitivity of about 92%.⁹ Conversely, the specificity of this maneuver is about 28%. In contrast, another maneuver, the *crossed straight-leg raise test*, has a sensitivity of only about 28% for detecting a herniated disc, but a specificity of about 80%. Thus, the presence of a positive crossed straight-leg test bolsters your confidence in diagnosing a herniated disc, while a negative straight-leg raise makes the diagnosis less likely.

See Table 23-4, Low Back Pain in Chapter 23, Musculoskeletal System, for discussion of these provocative tests, pp. 828–829.

Unfortunately, most single physical examination maneuvers and elements of the history lack either a high sensitivity or high specificity.

Predictive Values.

The typical clinical scenario faced by clinicians involves determining whether a patient actually has disease based on a test result that is either positive or negative. *How useful is the test in telling us whether the disease is present or absent?* This is called the *predictive value* and it links the sensitivity and specificity of the test with how common the disease in question is (*prevalence*). Predictive values can be *positive* or *negative*.⁷

- The **positive predictive value (PPV)** is the probability that a person with a positive test has the disease represented as $a/(a + b)$ from the first (test positive) row in the 2×2 table.

For example, a physical examination maneuver you can perform in adults with symptoms suspicious of carpal tunnel syndrome is the Phalen test, which has a PPV of 76%. This means that a patient with a positive Phalen test result has about a 76% probability of having carpal tunnel syndrome based on the gold-standard diagnostic test (i.e., an abnormal nerve conduction study).¹⁰

- The **negative predictive value (NPV)** is the probability that a person with a negative test does not have the disease represented as $d/(c + d)$ in the second (test negative) row in the 2×2 table.

As in the previous example, the Phalen test has an NPV of 56%, which means that among adults with a *negative* Phalen test, about 56% do not have carpal tunnel syndrome based on nerve conduction testing.¹⁰

Prevalence of Disease.

Although the predictive value statistics seem intuitively useful, they vary substantially according to the *prevalence of disease* (i.e., the proportion of patients in the disease present column). The prevalence is based on the characteristics of the patient population and the clinical setting. For example, the prevalence of many diseases will usually be higher among older populations and among patients being seen in specialist clinics or at referral hospitals.

Let us see how variability in the prevalence of a disease modifies the predictive values of diagnostic tests. For example, consider a physical examination maneuver, which has a sensitivity of 90% and specificity of 90%. You decide to perform this examination maneuver in a patient population of 1,000 in which the disease prevalence (proportion of subjects that have the disease) is 10%. Box 7-4 shows a 2×2 table set up with these parameters.

Box 7-4. Predictive Values: Prevalence of 10% with Sensitivity and Specificity = 90%

	Disease Present	Disease Absent	Total
Test positive	a 90	b 90	180
Test negative	c 10	d 810	820
Total	100	900	1,000

Sensitivity = $a/(a + c) = 90/100$ or 90%; specificity = $d/(b + d) = 810/900 = 90\%$

The PPV calculated from the test positive sensitivity row of the table would be $90/180 = 50\%$. This means that half of the people with a positive test have disease.

However, if the and specificity of the diagnostic test remained the same, but prevalence of the disease was only 1%, then the cells would look very different (Box 7-5).

Box 7-5. Predictive Values: Prevalence of 1% with Sensitivity and Specificity = 90%

	Disease Present	Disease Absent	Total
Test positive	a 9	b 99	108
Test negative	c 1	d 891	892
Total	10	990	1,000

Sensitivity = $a/(a + c) = 9/10$ or 90%; specificity = $d/(b + d) = 891/990 = 90\%$

Now the PPV calculated from the test positive row of the table would be $9/108 = 8.3\%$.

The consequence is that the great majority of positive tests are false positives—meaning most subjects with positive tests will not have disease. However, to determine that nondiseased patients have false positive results, they may have to undergo further definitive (gold-standard) diagnostic tests, which are often invasive, expensive, and potentially harmful. This has implications for patient safety and resource allocation because clinicians want to limit the number of nondiseased patients who undergo gold standard tests.

However, as shown by the example, predictive values will not necessarily provide us with sufficient guidance for using diagnostic tests across populations with differing disease prevalence.

Likelihood Ratios.

Fortunately, there are other ways to evaluate the performance of a diagnostic test—again elements of the clinical history and physical examination, laboratory tests, radiographic imaging, and procedures—that can account for the varying disease prevalence observed in different patient populations. One

way uses *likelihood ratio (LR)* statistics, defined as the probability of obtaining a given test result in a diseased patient divided by the probability of obtaining a given test result in a nondiseased patient.^{7,11} The LR tells us how much a test result changes the probability of having the disease of interest before the diagnostic test is performed (*pre-test disease probability*) to the probability of having the disease of interest after the diagnostic test is performed and its findings known (*post-test disease probability*).¹² In the general population, without taking a history or examining the patient, the pre-test probability is the *prevalence* of the disease in the population.

In the simplest case, we will assume that the test result is either positive or negative. Therefore, the *LR for a positive test* is the ratio of getting a positive test result in a diseased person divided by the probability of getting a positive test result in a nondiseased person. From the 2×2 table, we see that this is the same as saying the ratio of the true positive rate (sensitivity) over the false positive rate ($1 - \text{specificity}$). A higher value (much >1) indicates that a positive test is much more likely to be coming from a diseased person than from a nondiseased person, increasing our confidence that a person with a positive result has disease.

The *LR for a negative test* is the ratio of the probability of getting a negative test result in a diseased person divided by the probability of getting a negative test result in a nondiseased person.¹¹ From the 2×2 table, we see that this is the same as saying the ratio of the false negative rate ($1 - \text{sensitivity}$) divided by the true negative rate (specificity). A lower value (much <1) indicates that the negative test is much more likely to be coming from a nondiseased person than from a diseased person, increasing our confidence that a person with a negative result does not have disease.

Box 7-6. Interpreting Likelihood Ratios

Likelihood Ratios ^a	Effect on Pre- to Post-Test Probability
LRs >10 or <0.1	Generate large changes
LRs 5–10 or 0.1–0.2	Generate moderate changes
LRs 2–5 and 0.5–0.2	Generate small (sometimes important) changes
LRs 1–2 and 0.5–1	Alter the probability to a small degree (rarely important)

^a*Likelihood ratios* >1 are associated with positive results and an increased probability for disease. *Likelihood ratios* <1 are associated with negative results and a decreased probability of disease. A test with a *likelihood ratio of 1* provides no additional information about the probability of disease.

The magnitude of the LR provides an intuitive feeling for how strongly a given test result will raise (rule in) or lower (rule out) the likelihood of disease.¹² Box 7-6 shows how to interpret LRs based on how much a test result changes the pre- to post-test probabilities for disease.⁷

Applying Concepts to Evaluating Abdominal Pain.

The cholecystitis example on p. 195 used general terms to describe whether an element of the history, physical examination, or laboratory or imaging finding made the diagnosis more or less likely. However, each of these elements can be evaluated for their performance as a diagnostic test. Box 7-7 shows the LRs for the presence or absence of various elements from the physical examination.¹³

Box 7-7. Likelihood Ratios of Physical Examination Signs for Diagnosing Cholecystitis in Adult Patients with Abdominal Pain or Suspected Acute Cholecystitis

Finding	Sensitivity (%)	Specificity (%)	Likelihood Ratio if Finding Is	
			Present	Absent
Fever	2–44	37–83	Not significant	Not significant
RUQ tenderness	60–98	1–97	2.7	0.4
Murphy sign	48–97	48–98	3.2	0.6
RUQ mass	2–23	70–99	Not significant	Not significant

Adapted from McGee S, ed. Abdominal pain and tenderness. In: *Evidence-Based Physical Diagnosis*. 4th ed. Elsevier; 2018.

Figure 7-2 shows how the presence or absence of these physical findings can alter the probability for diagnosis.¹³ Elements of the history, laboratory, and

imaging study results can also be used to revise these probabilities.

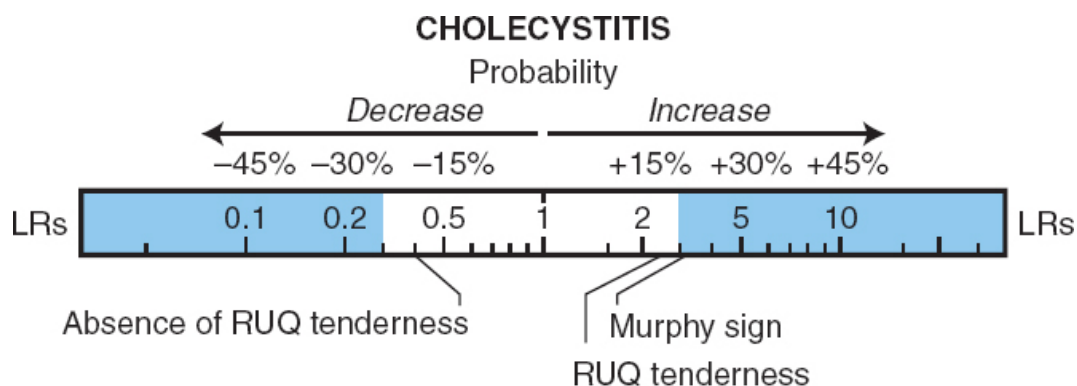

FIGURE 7-2. Revising probabilities for acute cholecystitis. (Reprinted from McGee S, ed. Abdominal pain and tenderness. In: *Evidence-Based Physical Diagnosis*. 4th ed. Elsevier; 2018:445–456.e444. Copyright © 2018 Elsevier. With permission.)

APPLYING CONCEPTS TO SCREENING TESTS

Throughout the regional examination chapters, you will find evidence-based recommendations for health promotion interventions, especially screening and prevention. These recommendations are also based on evidence from the clinical literature that can be evaluated according to criteria presented in this chapter. [Box 7-8](#) shows how LRs can be used to revise probabilities for disease with the example of breast cancer screening.

Box 7-8. How Likely Is It That a Woman with Abnormal Mammogram Has Breast Cancer?

CASE: A 57-year-old female at average risk for breast cancer has an abnormal mammogram. She wants to know the probability that she has breast cancer. The literature states that the baseline risk (prevalence) is 1%, the sensitivity of mammography is 90%, and the specificity is 91%. *What will you tell her?*

Fagan Nomogram

The Fagan nomogram provides a simple way to use LRs for revising probabilities ([Fig. 7-3](#)).¹⁴ With this nomogram, you read the pre-test

probabilities from the line on the left, then take a straight edge and draw a line from the pre-test probability through the LR in the middle line, and then read the post-test probability on the line on the right.



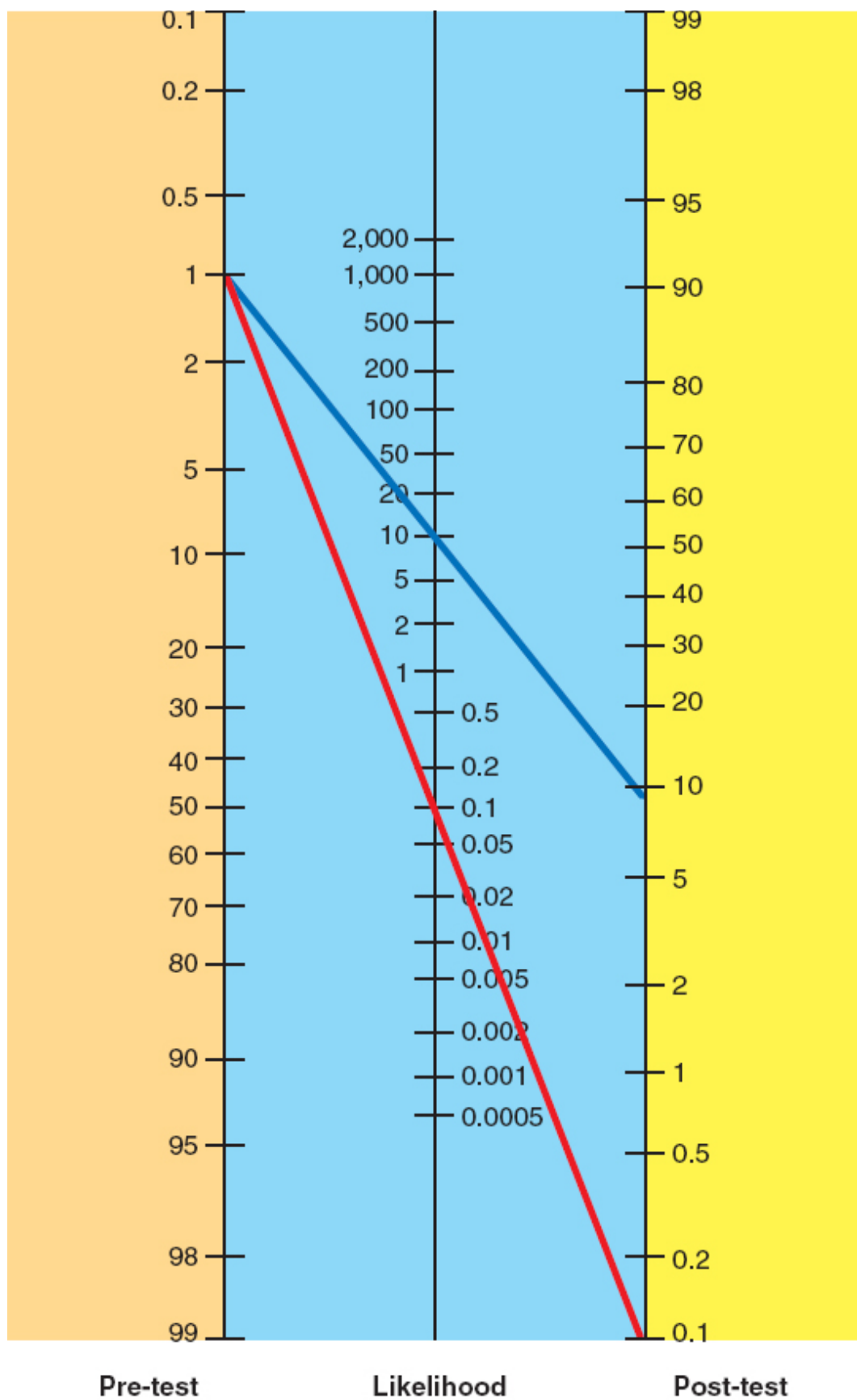

Probability (%)

Ratio

Probability (%)

FIGURE 7-3. Fagan nomogram. (Adapted from Fagan TJ. *N Engl J Med.* 1975;293(5):257. Copyright © 1975 Massachusetts Medical Society. Reprinted with permission from Massachusetts Medical Society.)

Box 7-9 shows how to apply the nomogram to the abnormal mammogram.

Box 7-9. Using the Fagan Nomogram to Answer the Mammography Question

The pre-test probability (prevalence) = 1% and the likelihood ratio for a positive test (sensitivity/[1 – specificity]) = 10. The blue line corresponds to the case of a positive test with a post-test probability of about 9%. If the mammogram result was negative (red line), then the LR for a negative test $([1 - \text{sensitivity}]/\text{specificity}) = 0.11$ and the post-test probability for breast cancer would be about 0.1%.

Natural Frequencies

Using frequency statements is another, perhaps more intuitive, alternative to LRs for determining how a test result will change the probability of disease (Box 7-10).^{15,16} *Natural frequencies* represent the joint frequency of two events, such as the number of patients with disease and the number of patients who have a positive test result.

Start by taking a large number of people (e.g., 100 or 1,000, depending on the prevalence) and break the number down into natural frequencies (i.e., how many of the people have disease, how many with disease will test positive, how many without disease will test positive).

Box 7-10. Using Natural Frequencies to Answer the Mammography Question

We begin by creating a 2×2 table based on a population of 1,000 women. The 1% prevalence means that 10 women will have breast cancer. The sensitivity of 90% means that 9 of the women with breast cancer will have an abnormal mammogram. The specificity of 91% means that 89 of the 990 women without breast cancer will still have an abnormal mammogram. The probability that a woman with an abnormal mammogram will have breast cancer is $9/(9 + 89) = \text{about } 9\%$.

Mammogram Result	Breast Cancer	No Breast Cancer	Total
Positive	9	89	98
Negative	1	901	902
	10	990	1,000

Source: Data compiled from Gigerenzer G. *BMJ*. 2011;343:d6386.

Reproducibility

Another characteristic of a diagnostic test is *reproducibility*.¹⁷ An important aspect of evaluating diagnostic elements of the history or physical examination is determining the reproducibility of the findings for diagnosing a clinical disorder.

When, for example, two clinicians perform the Murphy sign on a patient suspected as having acute cholecystitis, they may not always agree upon the presence of this finding. This raises the question of whether this finding is useful for diagnosing the clinical disorder of acute cholecystitis. By chance, if many patients are being examined, there will be a certain amount of agreement in the findings between the two clinicians. Understanding whether there is agreement well beyond chance, though, is important in knowing whether the finding is useful enough to support clinical decision making.

Kappa Score.

The *kappa score* measures the amount of agreement that occurs beyond chance.¹⁷ In Figure 7-4, let us say that the agreement between observers for a given abnormal physical examination finding based on chance is 50% (i.e., observers would agree 50% of the time by chance on whether the abnormal physical examination finding is present or absent). In our example, that abnormal physical examination finding is a positive Murphy sign. If our two clinicians agree 75% of the time on whether a patient suspected of having acute cholecystitis has a positive Murphy sign, this means that the *potential* agreement beyond chance is 50% and the actual observer agreement *beyond* chance is 25%.

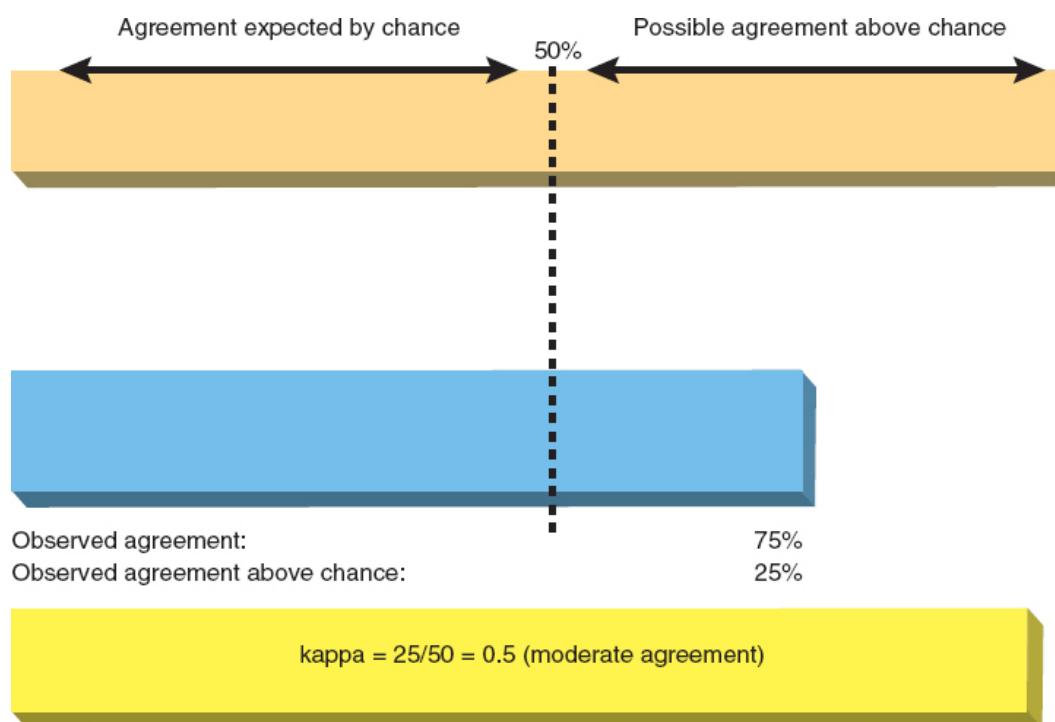

FIGURE 7-4. Kappa scores. (Reprinted with permission from McGinn T et al. *CMAJ*. 2004;171(11):1369–1373.)

The kappa level is then calculated as $25\%/50\% = 0.5$, which indicates moderate agreement. [Box 7-11](#) shows how to interpret kappa values.

Box 7-11. Interpreting Kappa Values

Value of Kappa	Strength of Agreement
<0.20	Poor
0.21–0.40	Fair
0.41–0.60	Moderate
0.61–0.80	Good
0.81–1.00	Excellent

The degree of agreement for routinely elicited findings can be quite variable; for example, kappa levels are 0.18 for detecting an S₃ gallop on cardiac auscultation¹⁸ and 0.80 in detecting palpable pulses in patients with peripheral arterial disease.¹⁹

Precision.

In the context of reproducibility, *precision* refers to being able to apply the same test to the same unchanged person and obtain the same results.⁸ Precision is often used when referring to laboratory tests. For example, when measuring a troponin level for cardiac ischemia, clinicians might use a particular cutoff level to decide whether to admit a patient to a coronary care unit. If the test results are imprecise, this could lead to admitting a patient without ischemic heart disease or sending a patient home with an ischemic event. A statistical test used to characterize precision is the *coefficient of variation*, defined as the standard deviation divided by the mean value. Lower values indicate greater precision.

CRITICALLY APPRAISING THE CLINICAL EVIDENCE

Throughout the book you will find health promotion sections that make recommendations based on guidelines issued by professional organizations such as those produced by the U.S. Preventive Services Task Force (USPSTF).²⁰ During your health care training, it is essential that you learn the process of *critically appraising* the clinical literature in order to be able to interpret new studies, recommendations, and guidelines as they appear throughout your professional career.

A widely accepted process for critically appraising the clinical literature appears in the Users' Guides to the Medical Literature.²¹ These experts in epidemiology, or the study of disease in populations, created a rigorous and standardized approach for evaluating studies. This approach has been applied to a wide range of clinical topics, including therapeutic and prevention trials, diagnostic tests, meta-analysis, economic analysis, and practice guidelines. This approach asks three basic questions:

1. Are the results valid (can you believe them)?
2. What are the results (magnitude and precision)?
3. How can you apply the results to patient care (generalizability)?

Are the Results Valid?

Understanding Bias. When evaluating study results, it is important to have a thorough understanding of *bias*, which is a systematic error in conducting a study that threatens the validity of the results. Studies with a low risk of bias provide the most valid evidence for clinical decision making and health promotion interventions. The key sources of bias in clinical research are selection bias, performance bias, detection bias, and attrition bias (Box 7-12).²²

Box 7-12. Types of Biases Affecting Evidence

Selection Bias

- Occurs when comparison groups have systematic differences in their baseline characteristics that can affect the outcome of the study
- Creates problems in interpreting observed differences in outcomes because they could result from the interventions or the baseline differences between groups
- Randomly allocating subjects to the intervention is the best approach to minimizing this bias

Performance Bias

- Occurs when there are systematic differences in the care received between comparison groups (other than the intervention)
- Creates problems in interpreting outcome differences
- Blinding subjects and providers to the intervention is the best approach to minimizing this bias

Detection Bias

- Occurs when there are systematic differences in efforts to diagnose or ascertain an outcome
- Blinding outcome assessors (ensuring that they are unaware of the intervention received by the subject) is the best approach to minimizing this bias

Attrition Bias

- Occurs when there are systematic differences in the comparison groups in the number of subjects who do not complete the study
- Failing to account for these differences can lead to incorrectly estimating the effectiveness of an intervention
- Using an intention-to-treat analysis, where all analyses consider all subjects who were assigned to a comparison group, regardless of whether they received or completed the intervention, can minimize this bias

What Are the Results?

Assessing Performance of a Treatment or Prevention Intervention. We have discussed the results found in studies of diagnostic tests. Guidelines for health promotion are usually based on clinical trials of therapy or prevention. Results from these studies are also calculated from a 2×2 table where the columns correspond to whether the subject developed the outcome and the rows correspond to whether the subject received (or was exposed to) the intervention (Box 7-13).

Box 7-13. 2×2 Table for Evaluating Studies of Treatment or Prevention

	Event Occurred	No Event	Total
Experimental group	a	b	a + b
Control group	c	d	c + d

The statistics used to characterize the performance of a treatment or prevention intervention include *relative risks*, *relative risk differences* (can be a reduction or increase, reflecting benefit or harm), *absolute risk differences* (can be a reduction or increase, reflecting benefit or harm), *numbers needed to treat*, and *numbers needed to harm* (Box 7-14).²³

Calculating these statistics from the 2×2 table begins with determining probabilities for outcomes.

Box 7-14. Statistics Used to Characterize the Performance of a Treatment or Prevention Intervention

- *Experimental event rate (EER)*, the probability that an intervention subject had the outcome, is described by $a/(a + b)$ from row 1 (experimental group).
- *Control event rate (CER)*, the probability that a control subject had the outcome, is $c/(c + d)$ from row 2 (control group).
- *Relative risk*, the probability of an outcome in the intervention group compared to the probability of an outcome in the control group, is expressed as the EER/CER .
- *Relative risk difference*, defined as $|CER - EER|/CER \times$ or $1 -$ the relative risk, which describes the proportion of baseline risk, is reduced/increased by the therapy.
- *Absolute risk difference*, the difference in outcome rates between the comparisons groups, is expressed by the $|CER - EER|$.
- *Number needed to treat (NNT)* is the reciprocal of the absolute risk difference (reported as a fraction) and is the number of subjects who need to be treated over a specific

period of time to prevent one outcome. If the intervention actually increases the risk for a bad outcome, then this statistic becomes the *number needed to harm (NNH)*.

An example of these calculations in [Box 7-15](#) is based on the results from the National Lung Screening Trial, which compared two ways of detecting lung cancer in subjects who were heavy smokers ages 55 to 74: either low-dose computed tomography (LDCT)—and standard chest x-ray (CXR). The outcome of interest (event) was death from lung cancer.²⁴ After three rounds of annual screening and about 7 years of follow-up, the LDCT (experimental) group had an event rate of 0.018 while the CXR (control) group had an event rate of 0.021.

The relative risk of dying from lung cancer with LDCT screening compared to CXR screening was $0.018/0.021 = 0.86$. The relative risk reduction was $1 - 0.86 = 0.14$, meaning that the risk of a lung cancer death among the LDCT group was 14% lower than in the CXR group. LDCT led to a reduction in lung cancer deaths, so we used the absolute risk reduction, which was reported as a decimal: $0.021 - 0.018 = 0.003$. The reciprocal of this value ($1/0.003$) gave us a number needed to screen of 333—meaning that screening 333 patients with LDCT prevented one lung cancer death. The number needed to screen (and treat) is always based on a specific period of time, so we should say that we need to screen 333 patients three times over 3 years with LDCT to prevent one lung cancer death after 7 years.

Box 7-15. 2 × 2 Table for Evaluating Lung Cancer Screening

Screening Test	Lung Death	Cancer No Lung Death	Cancer	Total
Low-dose computed tomography (LDCT)	18	982		1,000
Chest x-ray (CXR)	21	979		1,000

Source: National Lung Screening Trial Research Team et al. *N Engl J Med*. 2011;365(5):395–409.

How Can You Apply the Results to Patient Care?

Generalizability. The final point to consider when evaluating the quality of the literature is whether the results are generalizable (e.g., whether the study

results can be applied to your patients). To make this determination, you need to first look at the *demographics of the study subjects* (e.g., age, gender, race/ethnicity, socioeconomic status, clinical conditions). Then, you need to determine whether the demographics are similar enough to your patient to make the results applicable. You also need to determine whether the *intervention is feasible* in your setting. *Do you have the clinical expertise, technology, and capacity to offer the intervention?* Most importantly, you need to consider the *range of potential benefits and harm* associated with the intervention and decide whether the intervention is acceptable for your patient.

COMMUNICATING CLINICAL EVIDENCE TO PATIENTS

Healthcare providers need to be able to effectively communicate evidence on prognosis, treatments, diagnostic testing, and prevention in order to help patients understand their risks and options. Often, how information is framed can lead to misleading or uninformed patient decisions. In one study, respondents were given information on three different screening tests for unspecified cancers.²⁵ In fact, the benefits were identical, except that they were expressed differently. When the benefit of the test was presented in the form of relative risk reduction, 80% of people said they would likely accept the test. When the same information was presented in the form of absolute risk reduction and NNT, only 53% and 43%, respectively, would agree to testing. Clinicians must therefore present information in such a way as to reduce framing effects and encourage informed shared decision-making process.¹⁶ Several approaches for these discussions include the five As (ask, advise, assess, assist, and arrange) and FRAMES (feedback about personal risk, responsibility of patient, advice to change, empathetic style, promote self-efficacy).²⁶ Decision aids, which provide support for patients facing treatment or prevention decisions, increase knowledge, improve communication with clinicians, and increase confidence in making a decision.²⁷

See discussion of shared decision making in [Chapter 5, Clinical Reasoning, Assessment, and Plan](#), pp. 146–147.

REFERENCES

1. Haynes RB, Sackett DL, Gray JM, et al. Transferring evidence from research into practice: 1. The role of clinical care research evidence in clinical decisions. *ACP J Club*. 1996;125(3):A14–A16.
2. Geyman JP. Evidence-based medicine in primary care: an overview. *J Am Board Fam Pract*. 1998;11(1):46–56.
3. Richardson WS, Wilson M. The process of diagnosis. In: Guyatt G, Rennie D, Meade M, et al., eds. *Users' Guides to the Medical Literature: A Manual for Evidence-Based Clinical Practice*. 3rd ed. New York: McGraw-Hill Education; 2015.
4. Jain A, Mehta N, Secko M, et al. History, physical examination, laboratory testing, and emergency department ultrasonography for the diagnosis of acute cholecystitis. *Acad Emerg Med*. 2017;24(3):281–297.
5. Trowbridge RL, Rutkowski NK, Shojania KG. Does this patient have acute cholecystitis? *JAMA*. 2003;289(1):80–86.
6. Musana K, Yale SH. John Benjamin Murphy (1857–1916). *Clin Med Res*. 2005;3(2):110–112.
7. Furukawa TA, Strauss SE, Bucher HC, et al. Diagnostic tests. In: Guyatt G, Rennie D, eds. *Users' Guides to the Medical Literature: A Manual for Evidence-Based Clinical Practice*. 3rd ed. New York: McGraw-Hill Education; 2015.
8. Sackett DL, Haynes RB, Guyatt GH, et al. *Clinical Epidemiology. A Basic Science for Clinical Medicine*. 2nd ed. Boston, MA: Little, Brown and Company; 1991.
9. van der Windt DA, Simons E, Riphagen II, et al. Physical examination for lumbar radiculopathy due to disc herniation in patients with low-back pain. *Cochrane Database Syst Rev*. 2010; (2):CD007431.
10. MacDermid JC, Wessel J. Clinical diagnosis of carpal tunnel syndrome: a systematic review. *J Hand Ther*. 2004;17(2):309–319.
11. Richardson WS, Wilson MC, Keitz SA, et al. Tips for teachers of evidence-based medicine: making sense of diagnostic test results using likelihood ratios. *J Gen Intern Med*. 2008;23(1):87–92.
12. Parikh R, Parikh S, Arun E, et al. Likelihood ratios: clinical application in day-to-day practice. *Indian J Ophthalmol*. 2009;57(3):217–221.
13. McGee S. Abdominal pain and tenderness. In: *Evidence-Based Physical Diagnosis*. 4th ed. Philadelphia, PA: Elsevier; 2018.
14. Fagan TJ. Nomogram for Bayes theorem. *N Engl J Med*. 1975;293:257.
15. Gigerenzer G. What are natural frequencies? *BMJ*. 2011;343:d6386.
16. Gigerenzer G, Gaissmaier W, Kurz-Milcke E, et al. Helping doctors and patients make sense of health statistics. *Psychol Sci Public Interest*. 2007;8(2):53–96.
17. McGinn T, Guyatt G, Cook R, et al. Measuring agreement beyond chance. In: Guyatt G, Rennie D, Meade MO, et al, eds. *Users' Guides to the Medical Literature: A Manual for Evidence-Based Clinical Practice*. 3rd ed. New York: McGraw-Hill Education; 2015.
18. Lok CE, Morgan CD, Ranganathan N. The accuracy and interobserver agreement in detecting the 'gallop sounds' by cardiac auscultation. *Chest*. 1998;114(5):1283–1288.

19. Khan NA, Rahim SA, Anand SS, et al. Does the clinical examination predict lower extremity peripheral arterial disease? *JAMA*. 2006;295(5):536–546.
20. U.S. Preventive Services Task Force. Home. Available at <https://www.uspreventiveservicestaskforce.org>. Accessed May 23, 2019.
21. Guyatt G, Rennie D, Meade M, et al. *Users' Guides to the Medical Literature: A Manual for Evidence-Based Clinical Practice*. 3rd ed. New York: McGraw-Hill Education; 2015.
22. Higgins JPT, Altman DG, Sterne JAC. Assessing risk of bias in included studies. Cochrane Collaboration. Cochrane Handbook for Systematic Reviews of Interventions Website. Available at https://handbook-5-1.cochrane.org/chapter_8/8_assessing_risk_of_bias_in_included_studies.htm. Published 2011. Accessed April 1, 2019.
23. Alhazzani W, Walter SD, Jaeschke R, et al. Does treatment lower risk? Understanding the results. In: Guyatt G, Rennie D, Meade M, et al., eds. *Users' Guides to the Medical Literature: A Manual for Evidence-Based Clinical Practice*. 3rd ed. New York: McGraw-Hill Education; 2015.
24. National Lung Screening Trial Research Team; Aberle DR, Adams AM, Berg CD, et al. Reduced lung-cancer mortality with low-dose computed tomographic screening. *N Engl J Med*. 2011;365(5):395–409.
25. Sarfati D, Howden-Chapman P, Woodward A, et al. Does the frame affect the picture? A study into how attitudes to screening for cancer are affected by the way benefits are expressed. *J Med Screen*. 1998;5(3):137–140.
26. Searight R. Realistic approaches to counseling in the office setting. *Am Fam Physician*. 2009;79(4):277–284.
27. Stacey D, Legare F, Lewis K, et al. Decision aids for people facing health treatment or screening decisions. *Cochrane Database Syst Rev*. 2017;4:CD001431.

UNIT 2

Regional Examinations

CHAPTER 8

General Survey, Vital Signs, and Pain

The Bates' suite offers these additional resources to enhance learning and facilitate understanding of this chapter:

- *Bates' Pocket Guide to Physical Examination and History Taking*, 9th edition
- *Bates' Visual Guide to Physical Examination* (Vol. 5: General Survey and Vital Signs)
- thePoint online resources, for students and instructors:
<http://thepoint.lww.com>

HEALTH HISTORY: GENERAL APPROACH

This chapter focuses on patient concerns that accompany many disease processes collectively known as **constitutional symptoms**. The underlying etiologies of these common manifestations are often not confined to just one specific organ system but rather broadly affecting a patient's "constitution," or their physical state with regard to vitality, health, and strength.¹ These may include *fatigue, weakness, fever, chills, night sweats, weight loss or weight gain, and pain*. You should ask patients on a regular basis for these symptoms so that vigorous efforts can be made to diagnose, or at least treat, their complaints. Even if it is not possible to identify etiologies for these symptoms, aggressive strategies to control them may reduce their effect on health-related quality of life.²

Common or Concerning Symptoms

- Fatigue and weakness

- Fever, chills, night sweats
- Weight change
- Pain

Fatigue and Weakness

Fatigue is a nonspecific symptom with many causes. It refers to a sense of weariness or loss of energy that patients describe in various ways. “I don’t feel like getting up in the morning”...“I don’t have any energy”...“I can hardly get through the day”...“By the time I get to work, I feel as if I’ve already done a day’s work.” Because fatigue is a normal response to hard work, sustained stress, and grief, elicit the life circumstances in which it occurs. Fatigue unrelated to such situations requires further investigation.

Fatigue is a common symptom of depression and anxiety, but also consider infections (such as hepatitis, infectious mononucleosis, tuberculosis); endocrine disorders (hypothyroidism, adrenal insufficiency, diabetes mellitus); heart failure; chronic disease of the lungs, kidneys, or liver; electrolyte imbalance; moderate to severe anemia; malignancies; nutritional deficits; and medications.

Use open-ended questions to encourage the patient to fully describe what he or she is experiencing. Important clues about etiology often emerge from a good psychosocial history, exploration of sleep patterns, and a thorough review of systems.

Weakness is different from fatigue. It denotes a demonstrable loss of muscle power and will be discussed later with other neurologic symptoms (see [Chapter 24](#), Nervous System, pp. 907–909).

Weakness, especially if localized in a neuroanatomical pattern, suggests possible neuropathy or myopathy.

Fever, Chills, and Night Sweats

Fever refers to an abnormal elevation in body temperature (see p. 230 for definitions of normal). Ask about fever if the patient has an acute or chronic

illness. Find out if the patient has measured his or her temperature. Has the patient felt feverish or unusually hot, noted excessive sweating, or felt chilly and cold? Try to distinguish between feeling cold and a shaking chill with shivering throughout the body and chattering of teeth.

Recurrent shaking chills suggest more extreme swings in temperature and systemic bacteremia.

Feeling cold, goose bumps, and shivering accompany a *rising* temperature, whereas feeling hot and sweating accompany a *falling* temperature. Normally, the body temperature rises during the day and falls during the night. When fever exaggerates this swing, *night sweats* occur. Malaise, headache, and pain in the muscles and joints often accompany fever.

Feeling hot and sweating also accompany menopause. Night sweats occur in tuberculosis and malignancy.

Fever has many causes. Focus on the timing of the illness and its associated symptoms. Become familiar with patterns of infectious diseases that may affect your patient. Inquire about travel, contact with sick people, and other unusual exposures. Even medications may cause fever. By contrast, recent ingestion of aspirin, acetaminophen, corticosteroids, and nonsteroidal anti-inflammatory drugs may mask fever and affect the temperature recorded at the office visit.

In immunocompromised patients with sepsis, fever may be absent, low-grade, or drop below normal (*hypothermia*).

Weight Change

Weight change results from changes in body tissues or body fluid. Good opening questions include, “How often do you check your weight?” “How is it compared to a year ago?” If there are changes, ask, “Why do you think it has changed?” “What would you like to weigh?” If weight gain or loss appears to be a problem, ask about the amount of change, its timing, the setting in which it occurred, and any associated symptoms.

Rapid changes in weight, over a few days, suggest changes in body fluid, not tissue.

Weight Gain.

Weight gain occurs when caloric intake exceeds caloric expenditure over time and typically results in increased body fat. Weight gain can also reflect abnormal accumulation of body fluids, particularly when the gain is very rapid.

Edema from extravascular fluid retention is visible in heart failure, nephrotic syndrome, liver failure, and venous stasis.

Patients with a body mass index (BMI) of ≥ 25 kg/m² to 29 kg/m² are defined as *overweight*; those with a BMI ≥ 30 kg/m² are considered *obese*. For these patients, plan a thorough assessment to avert the many associated risks of morbidity and mortality.

See section on height, weight, and calculation of BMI on pp. 217–220.

Clarify the timing and evolution of the weight gain. Was the patient overweight as a child? Are the parents overweight? Ask about weight at life milestones like birth, kindergarten, high school or college graduation, military discharge, pregnancy, menopause, and retirement. Has a recent disability or surgery affected weight? What about depression or anxiety? Is there a change in sleep pattern or daytime drowsiness suspicious for sleep apnea?³ Establish the level of physical activity and results of prior attempts at weight loss. Assess eating patterns and dietary preferences.

Many drugs are associated with weight gain, such as tricyclic antidepressants; insulin and sulfonylurea; contraceptives, glucocorticoids, and progestational steroids; mirtazapine and citalopram, paroxetine; gabapentin and valproate; and metoprolol, atenolol and propranolol.

Review the patient's medications.

Weight Loss.

Explore any clinically **significant weight loss**, defined as loss of 5% or more of usual body weight over a 6-month period. Mechanisms include decreased food intake due to anorexia, depression, dysphagia, vomiting, abdominal pain, or financial difficulties; defective gastrointestinal (GI)

absorption or inflammation; and increased metabolic requirements. Ask about abuse of alcohol, cocaine, amphetamines, or opiates, or withdrawal from marijuana, all associated with weight loss. Heavy smoking also suppresses appetite.

Causes of weight loss include GI diseases; endocrine disorders (diabetes mellitus, hyperthyroidism, adrenal insufficiency); chronic infections, HIV/AIDS; malignancy; chronic cardiac, pulmonary, or renal failure; depression; and anorexia nervosa or bulimia.

Assess food intake. Has it been normal, dropped, or even increased?

Pursue a thorough psychosocial history. Who cooks and shops for the patient? Where does the patient eat? With whom? Are there any problems with obtaining, storing, preparing, or chewing food? Does the patient avoid or restrict certain foods for medical, religious, or other reasons?

Weight loss with relatively high food intake suggests diabetes mellitus, hyperthyroidism, or malabsorption. Consider also binge eating (bulimia) with clandestine vomiting.

Poverty, old age, social isolation, physical disability, emotional or mental impairment, lack of teeth, ill-fitting dentures, alcoholism, and drug abuse increase risk of malnutrition.

Check the medication history.

Drugs associated with weight loss include anticonvulsants, antidepressants, levodopa, digoxin, metformin, and thyroid medication.⁴

Be alert for symptoms and signs of *malnutrition*. These may be subtle and nonspecific, such as weakness, easy fatigability, cold intolerance, flaky dermatitis, and ankle swelling. Securing a good diet history of eating patterns and quantities is essential. Ask general questions about intake at different times throughout the day, such as “What do you typically eat for lunch?” “What do you eat for a snack?” “When?”

See Chapter 6, Health Maintenance and Screening, pp. 169–172.

Pain

Pain is one of the most common presenting symptoms in office practice. The most frequent causes are low back pain, headache or migraine, and knee and neck pain; prevalence varies by ethnicity and socioeconomic status. Localizing symptoms, the “seven attributes of every symptom,” and the psychosocial history are essential to your physical examination, assessment, and a comprehensive management plan.

See section on Acute and Chronic Pain, p. 232, for an approach to assessment.

PHYSICAL EXAMINATION: GENERAL APPROACH

The skills of observation begin with the opening moments of the patient encounter. The best clinicians continually sharpen their powers of observation and description of the encounter. As you talk with and examine the patient, heighten your focus on the patient’s mood, build, and behavior. These details enrich and deepen your emerging clinical impression. Your goal is to describe the distinguishing features of the patient so clearly that colleagues can spot the patient in a crowd of strangers, avoiding clichés like “middle-aged gentleman” and uninformative statements such as “in no acute distress.”

TECHNIQUES OF EXAMINATION

Key Components of the General Survey, Vital Signs, and Pain Assessment

- Perform a general survey (appearance, apparent state of health, discomfort or distress, skin color, dress, grooming and personal hygiene, facial expression, odors, posture, and gait and motor activity).
- Measure height and weight and calculate BMI.
- Measure blood pressure using a sphygmomanometer.
- Select the appropriate blood pressure–measuring device.
 - Prepare the patient and setting.
 - Select the correct size blood pressure cuff.
 - Position the arm and cuff appropriately.
 - Use the palpated radial pulse obliteration pressure to estimate systolic blood pressure.
 - Position the stethoscope diaphragm or bell over the brachial artery.
 - Inflate the cuff rapidly to target level followed by gradual deflation.
 - Identify systolic and diastolic blood pressures.
 - Average two or more readings.
 - Measure blood pressure in both arms at least once.
- Measure orthostatic blood pressure (if indicated).
- Examine arterial pulses, heart rate, and rhythm.
- Observe rate, rhythm, depth, and effort of breathing.
- Measure core body temperature (oral, tympanic, rectal, or temporal).
- Assess acute and chronic pain (if indicated).

General Survey

The **general survey** of the patient's appearance, height, and weight begins with the opening moments of the patient encounter, but your observations of the patient's appearance often crystallize as you start the physical examination.

Many factors contribute to the patient's body habitus: socioeconomic status, nutrition, genetic makeup, physical fitness, mood state, early illnesses,

gender, geographic location, and age cohort. Nutritional status affects many of the characteristics you scrutinize during the general survey: height and weight, blood pressure, posture, mood and alertness, facial coloration, dentition and condition of the tongue and gingiva, color of the nail beds, and muscle bulk, to name a few. Your assessment of height, weight, BMI, and risk for obesity should be routine for each patient in your clinical practice.

Recall your observations from the first moments of the encounter that you have been refining throughout your assessment. Does the patient hear you when greeted in the waiting room or examination room? Rise with ease? Walk easily or stiffly? If hospitalized when you first meet, what is the patient doing—sitting up and watching television? ... or lying in bed? ... What do you see in the room—a magazine? ... candy bars or chips? ... photos of loved ones? ... a religious image or object? ... multiple beverage containers? ... or nothing at all? Each observation raises questions or hypotheses to consider as your assessment unfolds.

General Appearance

Apparent State of Health. Try to make a general judgment based on observations throughout the encounter. Support it with the significant details.

Is the patient acutely or chronically ill, frail, or fit and robust?

Level of Consciousness. Is the patient awake, alert, and responsive to you and others in the environment? If not, promptly assess the level of consciousness.

See Chapter 24, Nervous System, Level of Consciousness, pp. 896–897.

Apparent State of Discomfort or Distress. Does the patient show evidence of the problems listed below?

- Cardiac or respiratory distress
- Pain
- Anxiety or depression

Is there clutching of the chest, pallor, diaphoresis, labored breathing, wheezing, or coughing?

Is there wincing, diaphoresis, protectiveness of a painful area, grimacing, or an unusual posture favoring one limb or region of the body? Are there anxious facial expressions, fidgety movements, cold moist palms, inexpressive or flat affect, poor eye contact, or psychomotor slowing?

See Chapter 9, Cognition, Behavior, and Mental Status, pp. 246–250.

Skin Color and Obvious Lesions. Inspect for any changes in skin color, scars, plaques, or nevi.

Pallor, cyanosis, jaundice, rashes, bruises, or mottling of the extremities should be pursued. See Chapter 10, Skin, Hair, and Nails, pp. 283–285.

Dress, Grooming, and Personal Hygiene. How is the patient dressed? Is the clothing suitable for the temperature and weather? Is it clean and appropriate to the setting?

Excess clothing may reflect the cold intolerance of hypothyroidism, hide skin rash or needle marks, mask anorexia, or signal personal lifestyle preferences.

Notice the patient's shoes. Are there cutouts or holes? Are the shoes run-down?

Holes or slippers suggest gout, bunions, edema, or other painful foot conditions. Run-down shoes can contribute to foot and back pain, calluses, falls, and infection.

Is the patient wearing unusual jewelry? Are there body piercings?

Copper bracelets and magnetic wrist straps suggest joint pain.⁵ Tattoos and piercings may be associated with risk-taking behavior in adults.⁶

Note the patient's hair, fingernails, and use of makeup. They may be clues to the patient's personality, mood, lifestyle, and self-regard.

Bitten fingernails may reflect stress.

Do personal hygiene and grooming seem appropriate for the patient's age, lifestyle, and occupation?

Neglected appearance may appear in depression and dementia but should be compared with the patient's norm.

Facial Expression. Observe the facial expression at rest, during conversation and social interactions, and during the physical examination. Watch closely for eye contact. Is it natural? ... sustained and unblinking? ... averted quickly? ... absent?

Watch for the stare of hyperthyroidism, the immobile facies of parkinsonism, and the flat or sad affect of depression. Decreased eye contact may be culture-specific or suggest anxiety, fear, or sadness.⁷

Odors of the Body and Breath. Odors can be important diagnostic clues, like the fruity odor of diabetes or the scent of alcohol.

Breath odors can reveal the presence of alcohol or acetone (diabetes), pulmonary infections, uremia, or liver failure.

Never assume that alcohol on a patient's breath explains changes in mental status or neurologic findings.

These changes can have serious but treatable causes such as hypoglycemia, subdural hematoma, or *postictal state* (the abnormal condition occurring between the end of an epileptic seizure and return to baseline condition).

Posture, Gait, and Motor Activity. What is the patient's preferred posture?

Patients often prefer sitting upright in left-sided heart failure and leaning forward with arms braced (*tripod position*) in chronic

obstructive pulmonary disease (COPD) or acute pericarditis.

Is the patient restless or quiet? How often does the patient change position?

Anxious patients appear agitated and restless. Patients in pain often avoid movement.

Is there any involuntary motor activity? Are some body parts immobile? Which ones?

Look for tremors, other involuntary movements, or paralysis. See Chapter 24, Nervous System, Table 24-4, Tremors and Involuntary Movements, pp. 912–913.

Does the patient walk smoothly, with comfort, self-confidence, and balance, or is there a limp, fear of falling, loss of balance, or any movement disorder?

An impaired gait increases risk of falls. See Chapter 24, Nervous System, Table 24-9, Abnormalities of Gait and Posture, pp. 924–925.

Height and Weight.

Note any changes in height or weight over time.

Is the patient unusually short or tall? Is the build slender, muscular, or stocky? Is the body symmetric? Note the general body proportions.

Watch for very short stature in Turner syndrome, childhood renal failure, and achondroplastic and hypopituitary dwarfism; long limbs in proportion to the trunk in hypogonadism and Marfan syndrome; and height loss in osteoporosis and vertebral compression fractures.

Is the patient emaciated, slender, overweight, or obese? If the patient is obese, is the fat distributed evenly, concentrated over the upper torso, or settled around the hips?

There is generalized fat distribution in simple obesity and truncal fat with relatively thin limbs in Cushing syndrome and metabolic syndrome.

Make note of any weight changes.

Causes of weight loss include malignancy, diabetes mellitus, hyperthyroidism, chronic infection, depression, diuresis, and successful dieting.

Measuring Height and Weight. Height and weight are fundamental in nutrition screening as well as interventions that may arise from treatment including accurate drug dosage, body fluid gain or loss, and fluid requirements.⁸

Measure the patient's height and weight to determine the BMI (Figs. 8-1 and 8-2). You should use proper technique with appropriate equipment that is regularly calibrated to ensure accuracy (Boxes 8-1 and 8-2).



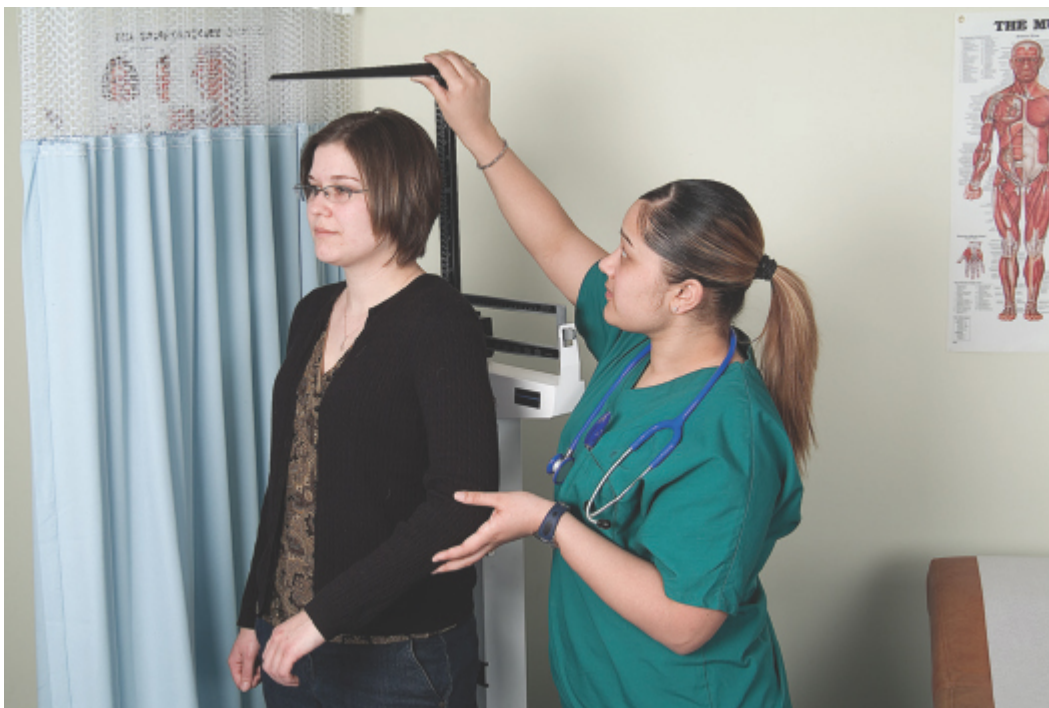

FIGURE 8-1. Measuring the height using a stadiometer. (From Springhouse. *Lippincott's Visual Encyclopedia of Clinical Skills*. Wolters Kluwer Health/Lippincott Williams & Wilkins; 2009:232.)



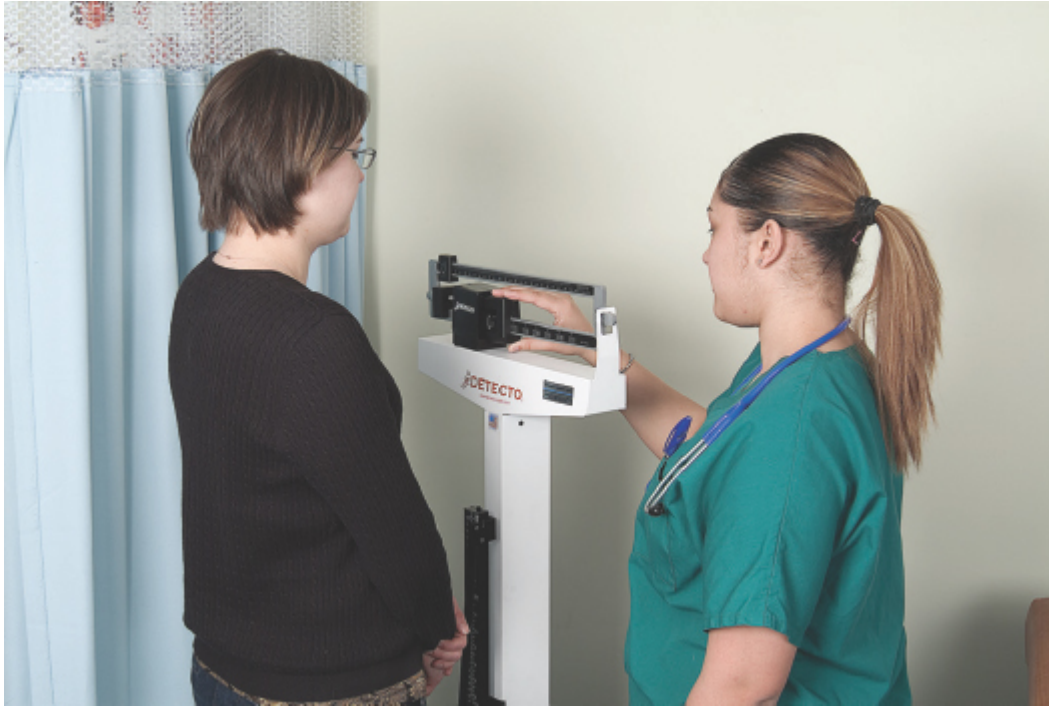

FIGURE 8-2. Measuring the weight using a standing scale. (From Springhouse. *Lippincott's Visual Encyclopedia of Clinical Skills*. Wolters Kluwer Health/Lippincott Williams & Wilkins; 2009:232.)

Calculating the BMI. Use your measurements of height and weight to determine **body mass index (BMI)**. Body fat consists primarily of adipose in the form of triglycerides and is stored in subcutaneous, intra-abdominal, and intramuscular fat deposits that are difficult to measure directly. The BMI incorporates estimated but more accurate measures of body fat than weight alone. The National Institutes of Health cautions that people who are very muscular can have a high BMI, but still be healthy. Likewise, the BMI for older adults and those with low muscle mass may appear inappropriately “normal.”

See [Chapter 6, Health Maintenance and Screening](#), for discussion of Optimal Weight, Nutrition, and Diet, pp. 173–175.

Box 8-1. Determining the Patient's Height⁹

- **Stadiometers** are devices specifically designed for the accurate measurement of height. Ask the patient to stand on the stadiometer, facing forward as tall and straight as possible with arms hanging loosely at the sides.

- The patient's feet should be flat on the baseplate of the stadiometer and positioned slightly apart, in line with the hips, to aid balance.
- The patient's knees should be straight, and the buttocks and shoulders should touch the stadiometer.
- Ensure the patient's head is in the midline position—an imaginary line from the center of the earhole to the lower border of the eye socket.
- Bring the headplate down onto the head, ensuring it rests on the crown of the head (i.e., the top back half).
- Read the measurement. Your eyes should be level with the counter/pointer and measurement read to the nearest 1 mm.
- Record the measurement and assist the patient off the stadiometer.
- Should you be making repeated measurements on the same individual on different days, it is advisable to measure at the same time of day if possible. Throughout the day, height decreases due to compression of the spine.

Box 8-2. Determining the Patient's Weight¹⁰

- Ask the patient to remove shoes and outdoor garments as appropriate. If weighing a patient with a stoma or catheter bag, ensure it is emptied beforehand.
- Ensure the scales are balanced, or display zero, before weighing the patient.
- The patient should remain as still as possible while being weighed. Monitor to ensure that:
 - Clothing is not touching any fixed part of the scales or surroundings.
 - Body weight is not supported on an object (e.g., a walking stick or wall) and the patient's feet are not placed on the floor (when using chair scales).
- Once the scales register a weight, record the reading on the scales in the appropriate documentation.
- Once accurate weight is recorded, assist the patient to move away from the weighing scale. Ensure that he or she is dressed appropriately and comfortable at the end of procedure.
- When monitoring periodical weight change, ensure the patient always wears clothing of similar weight.

To determine the BMI, choose the method best suited to your practice. Use a standard BMI table or the electronic medical record software, which frequently shows the BMI automatically.¹¹ You can also calculate the BMI as shown below with the weight in kilograms and height in meters.

$$\text{BMI} = \frac{\text{Weight (kg)}}{\text{Height (m}^2\text{)}}$$

Conversion formulas: 1 lb = 0.45 kg; 1 in = 2.54 cm; 100 cm = 1 m.

You may also use the online BMI Calculator¹² from the National Institutes of Health—National Heart, Lung, and Blood Institute available at https://www.nhlbi.nih.gov/health/educational/lose_wt/BMI/bmicalc.htm

Then classify the BMI according to the national guidelines (Box 8-3).

Box 8-3. Classification of Overweight and Obesity by BMI¹³

Obesity Class		BMI (kg/m ²)
Underweight		<18.5
Normal		18.5–24.9
Overweight		25.0–29.9
Obesity	I	30.0–34.9
	II	35.0–39.9
Extreme obesity	III	≥40

If the BMI is *above 25 kg/m²*, assess the patient for additional risk factors for heart disease and other obesity-related diseases: hypertension, high low-density lipoprotein (LDL) cholesterol, low high-density lipoprotein (HDL) cholesterol, high triglycerides, high blood glucose, family history of premature heart disease, physical inactivity, and cigarette smoking.

Vital Signs

The **vital signs**—blood pressure, heart rate, respiratory rate, and temperature—provide critical initial information that often influences the tempo and direction of your evaluation. If already recorded by office staff, review the vital signs promptly at the outset of the encounter. If the vital signs are abnormal, you will often retake them yourself during the visit. Learn the techniques that ensure accuracy when you measure the vital signs, described in the pages to follow.

See Chapter 16, Cardiovascular System, Table 16-4, Abnormalities of the Arterial Pulse and Pressure Waves, p. 546.

Blood Pressure

Blood Pressure Measurement. The accuracy of blood pressure (BP) measurements varies according to how these measurements are taken. Office screening with manual and automated cuffs remains common, but elevated readings increasingly require confirmation with home and ambulatory monitoring (Box 8-4).

See Out-of-Office and Self-Monitoring of Blood Pressure, pp. 227–228.

Box 8-4. In-Office Methods for Measuring Blood Pressure

Method	Features
Auscultatory office blood pressure with aneroid or mercury blood pressure	<ul style="list-style-type: none">▪ Common, inexpensive▪ Subject to patient anxiety (“white coat hypertension”), observer technique, cuff recalibration every 6 months▪ Requires measurements over several visits▪ Ambulatory or home monitoring needed to detect masked hypertension▪ Single measurements with sensitivity and specificity of 75% compared to ambulatory monitoring¹⁴
Automated oscillometric office blood pressure	<ul style="list-style-type: none">▪ Requires optimal patient positioning, cuff size and placement, and device calibration▪ Takes multiple measurements over short period▪ Requires confirmatory measurements to reduce misdiagnosis▪ Comparable sensitivity and specificity to manual measurements¹⁴

Selecting the Appropriate Blood Pressure–Measuring Device (Sphygmomanometer). Measure the blood pressure using a **sphygmomanometer**. Take the time to ensure that your BP measurement will be accurate. Proper technique is important and reduces the inherent variability arising from the patient or examiner, the equipment, and the procedure itself.¹⁴

See Chapter 4, Physical Examination, Box 4-2, Tools of the Trade: Instruments and Supplies for the Physical Examination, pp. 116–118.

To detect blood pressure, an accurate instrument is essential. No matter which device you use, all measuring instruments should be routinely calibrated using international protocols for accuracy and continued reliable use in clinical settings.^{15,16}

Two types are currently used to measure blood pressure: manual or digital sphygmomanometers. With *manual sphygmomanometers* (either mercury or aneroid), a stethoscope is required to auscultate both the systolic and diastolic pressures. *Mercury sphygmomanometers*, although still considered the gold standard, have primarily been replaced in most clinical settings with aneroid sphygmomanometers due to safety concerns from accidental breakage of the glass column that contains the mercury. **Aneroid (“without fluid”) sphygmomanometers** use mechanical parts to transmit the pressure in the cuff to a dial. These aneroid devices, however, can be knocked out of calibration more easily than mercury ones and should be recalibrated every 6 months for continued accuracy.¹⁷

Digital sphygmomanometers utilize oscillometric technique to measure blood pressure.¹⁸ They do not require a stethoscope. The cuff is inflated and deflated electronically, and a transducer in the device detects the pressure wave generated by the brachial arterial wall. The systolic and diastolic pressures are calculated electronically using an algorithm producing a digital BP readout.

The BP measurement techniques that follow mostly apply to the use of manual sphygmomanometers.

Preparing the Patient and the Setting. The examining room should be quiet and comfortably warm. The patient should be seated comfortably, with the back supported and legs uncrossed. The patient should avoid smoking, caffeine, or exercise for 30 minutes prior to measurement ([Box 8-5](#)). The patient should rest for 5 minutes prior to measuring the BP.¹⁹

Selecting the Correct Size Blood Pressure Cuff. It is important for clinicians and patients to use a cuff that fits the patient’s arm. Follow the guidelines outlined here for selecting the correct size:

If the cuff is *too small* (narrow), the blood pressure will read *high*; if the cuff is *too large* (wide), the blood pressure will read *low* on a small arm and *high* on a large arm.

- The standard cuff is 12 × 23 cm, appropriate for arm circumferences up to 28 cm.
- Width of the inflatable bladder of the cuff should be about 40% of upper arm circumference (about 12 to 14 cm in the average adult).
- Length of the inflatable bladder should be about 80% of upper arm circumference (almost long enough to encircle the arm).

For patients with *large arm circumferences*, use a cuff 16 cm in width.²¹ If the upper arm is short despite a large circumference, use a thigh cuff or a very long cuff. If the arm circumference is >50 cm and not amenable to use of a thigh cuff, wrap an appropriately sized cuff around the forearm, hold the forearm at heart level, and feel for the radial pulse.²² For the patient with a *very small arm circumference*, consider using a pediatric cuff. Other options include using a Doppler probe at the radial artery or an oscillometric device.

Positioning the Arm and Cuff Appropriately. The arm selected should be free of clothing, fistulas for dialysis, or lymphedema from axillary node dissection or radiation therapy. Palpate the brachial artery to confirm a viable pulse and position the arm so that the brachial artery, at the antecubital crease, is at heart level. If the patient is seated, rest the arm on a table a little above the patient's waist or roughly level with the fourth interspace at its junction with the sternum; if standing, try to support the patient's arm at the midchest level. With the arm at the appropriate level, center the inflatable bladder over the brachial artery. The lower border of the cuff should be about 2.5 cm above the antecubital crease. Secure the cuff snugly. Slightly flex the patient's arm at the elbow.

A loose cuff or a bladder that balloons outside the cuff leads to falsely high readings.

Box 8-5. Potential Sources of Inaccuracy in the Measurement of Adult Blood Pressure in Clinical Settings²⁰

	Effect on Systolic BP	Effect on Diastolic BP
Patient-Related Factors		
Acute meal ingestion	↓	↓
Acute alcohol ingestion	↓	↓
Acute caffeine use	↑	↑
Acute nicotine use or exposure	↑	↑
Bladder distention	↑	↑
Cold exposure	↑	↑
Paretic arm	↑	↑
White coat effect	↑	↑
Procedure-Related Factors		
Insufficient rest period	↑	↑
Legs crossed at knees	↑	↑
Unsupported arm	↑	↑
Arm lower than heart level	↑	↑
Talking during measurement	↑	↑
Incorrect smaller cuff size	↑	↑
Incorrect larger cuff size	↓	↓
Stethoscope under cuff	↑	↓
Fast cuff deflation rate (>3 mm Hg/sec)	↑	↓
Unsupported back	No effect	↑
Excessive pressure on stethoscope head	No effect	↑

Other factors that may contribute to measurement errors include: *Device-related factors* (such as device model inaccuracy, integrity and calibration); reliance on a single measurement; interarm variability; and *observer-related factors* including observer hearing deficit, Korotkoff sound interpretation (e.g., phase IV instead of phase V, increase in DBP), and terminal digit preference for zero—a preference to round BP readings to a specific end digit, usually zero (e.g., records 120 mm Hg when the device shows a value between 117 and 122 mm Hg).

Using the Palpated Radial Pulse Obliteration Pressure to Estimate Systolic Blood Pressure. To decide how high to raise the cuff pressure, first estimate the systolic blood pressure (SBP) by palpating the radial artery.¹³ As you palpate the radial artery with the fingers of one hand, rapidly inflate the cuff until the

pulse disappears. When using an aneroid device, hold the dial so that it faces you directly. Read this pressure on the manometer *and add 30 mm Hg. Remember this sum value.* Use this value as your *target level* for subsequent inflations to minimize patient discomfort from unnecessarily high cuff pressures. Deflate the cuff promptly and completely and wait for 15 to 30 seconds.

This palpatory technique also avoids the occasional error caused by an *auscultatory gap*—a silent interval that may be present between the systolic and the diastolic pressures (Fig. 8-3).

An auscultatory gap is associated with arterial stiffness and atherosclerotic disease.²³

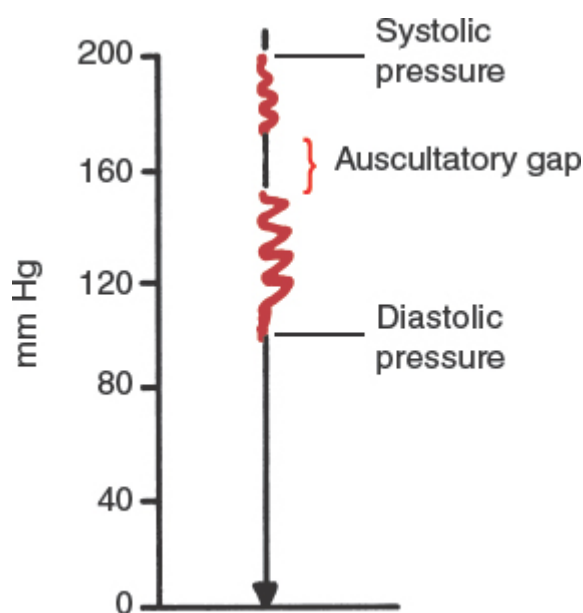

FIGURE 8-3. Auscultatory gap.

Positioning the Stethoscope Diaphragm or Bell Over the Brachial Artery. Now place the diaphragm or bell of your stethoscope lightly over the brachial artery, taking care to make an air seal with the full rim (Fig. 8-4). There should be a 2- to 3-cm space for the stethoscope between the lower end of the cuff and the antecubital fossa.¹⁸



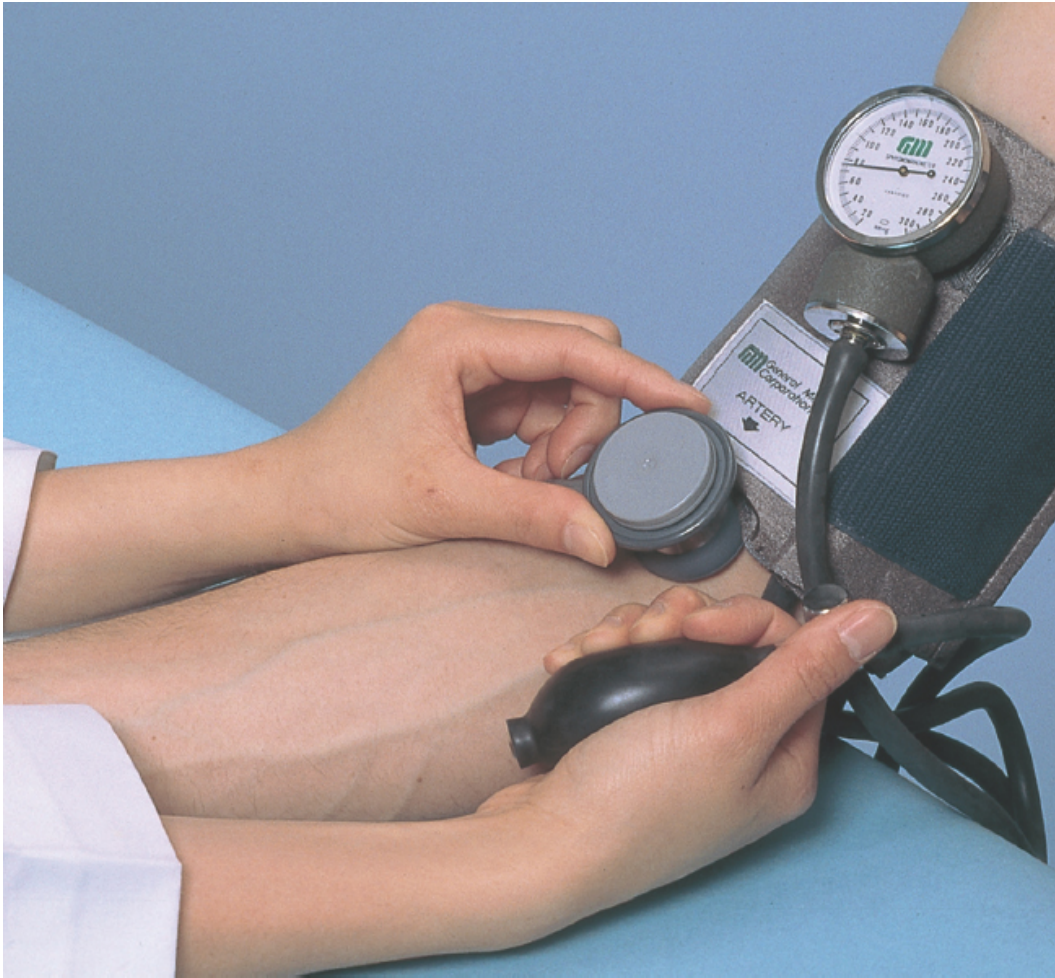

FIGURE 8-4. Properly positioned arm and stethoscope over the brachial artery.

If you find an auscultatory gap, record your findings completely (e.g., 200/98 mm Hg with an auscultatory gap from 170 to 150 mm Hg).

An unrecognized auscultatory gap may lead to serious underestimation of SBP (150 instead of 200 in the example below) or overestimation of diastolic blood pressure (DBP).

Inflating the Cuff Rapidly to Target Level Followed by Gradual Deflation. Inflate the cuff again rapidly to the target level, and then deflate the cuff slowly at a rate no faster than 2 to 3 mm Hg per second. Avoid slow or repetitive inflations of the cuff because the resulting venous congestion can cause false readings.

By making the sounds less audible, venous congestion may produce artificially low systolic and high diastolic pressures.

Identifying the Systolic and Diastolic Blood Pressures. Note the level when you hear faint, repetitive, clear tapping **Korotkoff sounds** (*phase I*) that gradually increase in intensity for at least two consecutive beats. This is the *SBP*. Do not use the upward deflections of the needle or mercury column on the manometer to measure systolic pressure. This will be followed by a brief period (*phases II and III*) during which the sounds soften and acquire a swishing quality that may become crisper to regain, or even exceed, the intensity of phase I.

Continue to deflate the cuff slowly until the Korotkoff sounds become muffled (*phase IV*) and disappear (*phase V*). To confirm the disappearance point, listen as the pressure falls another 10 to 20 mm Hg. Then deflate the cuff rapidly to zero. The disappearance point (phase V), which is usually only a few mm Hg below the muffling point, provides the best estimate of the *DBP* (Fig. 8-5).

Occasionally, as in aortic regurgitation, the sounds never disappear. If the difference is 10 mm Hg or greater, record both figures (e.g., 154/80/68).

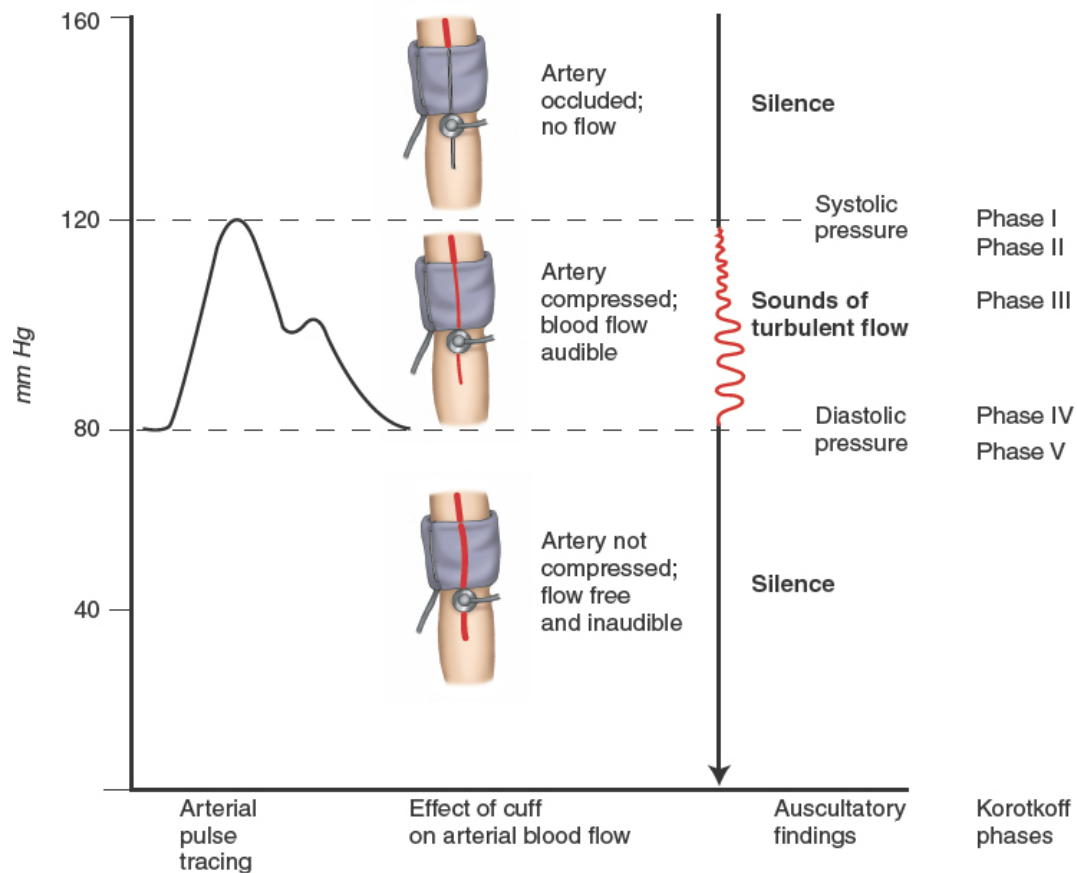

FIGURE 8-5. Auscultating systolic (phase I) and diastolic (phase V) Korotkoff sounds.

Blood pressure in adults should be categorized as normal if SBP is <120 mm Hg and DBP is <80 mm Hg.¹⁴

BP 120–129/<80 mm Hg should be categorized as elevated, 130–139/80–89 mm Hg as stage 1 hypertension, and $\geq 140/90$ mm Hg as stage 2 hypertension.¹⁴

When you hear weak Korotkoff sounds, consider erroneous placement of your stethoscope, failure to make full skin contact with the bell, and venous engorgement of the patient's arm from repeated inflations of the cuff. If you cannot hear Korotkoff sounds at all, alternative methods using a Doppler probe or direct arterial pressure tracings may be necessary.

Also consider the possibilities of severe vascular disease or shock for inaudible Korotkoff sounds.

In rare cases, patients are pulseless due to occlusive disease in the arteries of all the limbs from Takayasu arteritis, giant cell arteritis, or atherosclerosis.

Read both the systolic and the diastolic levels. *Wait for at least 1 minute and repeat. Average your readings.* The first reading in a series is usually the highest. Additional readings should be taken if the difference between the first two is >5 mm Hg.¹⁸

Normally, there may be a difference in pressure measurements of 5 mm Hg and sometimes up to 10 mm Hg on the arms of the same patient. **Measure blood pressure in both arms at least once.** Subsequent readings for the patient should be made on the arm with the higher pressure.

A pressure difference of more than 10 to 15 mm Hg occurs in subclavian steal syndrome, supralvalvular aortic stenosis, and aortic dissection and should be investigated.

Classifying Normal and Abnormal Blood Pressure. In 2013, the *Eighth Joint National Committee (JNC 8)* issued the JNC 8 report based on rigorous scientific review of clinical trial data.¹⁴ This guideline recommends classifying BP into four categories (**Box 8-6**). When the systolic and diastolic levels fall in different categories, use the higher category. For example, 170/88 mm Hg is stage 2 hypertension; 136/78 mm Hg is stage 1 hypertension.

Box 8-6. Blood Pressure Categories for Adults (JNC 8)¹⁴

Category ^a	Systolic (mm Hg)		Diastolic (mm Hg)
Normal	<120	and	<80
Elevated	120–129	and	<80
Stage 1 hypertension	130–139	or	80–89
Stage 2 hypertension	≥140	or	≥90

Patients with SBP and DBP in two categories should be designated to the higher BP category.

^aBP indicates blood pressure (based on an average of ≥2 careful readings obtained on ≥2 occasions).

Low Blood Pressure. Interpret relatively low levels of blood pressure in the light of past readings and the patient's clinical state.

A pressure of 110/70 mm Hg would usually be normal but could also indicate significant hypotension if past pressures have been high.

Orthostatic Blood Pressure Measurements. If indicated, perform orthostatic BP measurements to assess *orthostatic* or *postural hypotension*, common in older adults. Measure BP in two positions—*supine* after the patient is resting from 3 to 10 minutes, then within 3 minutes once the patient *stands up*. Normally, as the patient rises from the horizontal to the standing position, SBP drops slightly or remains unchanged, whereas DBP rises slightly.

Orthostatic hypotension is a sustained reduction in SBP of at least 20 mm Hg or in DBP of at least 10 mm Hg within 3 minutes of standing.^{24–26}

Causes of orthostatic hypotension include drugs, moderate or severe blood loss, prolonged bed rest, and diseases of the autonomic nervous system.

See Chapter 27, Older Adult, pp. 1143–1144.

Other examination techniques that utilize blood pressure measurements as clinical assessments are discussed in their individual regional examination chapters (e.g., ankle–brachial index, pulsus paradoxus, and pulsus alternans).

See Chapter 16, Cardiovascular System, pp. 510–513, ankle-brachial index, and Chapter 17, Peripheral Vascular System, pp. 561–563.

Special Patient-Related Situations

White Coat Hypertension. **White coat hypertension** (*isolated clinic hypertension*) is defined as BP $\geq 140/90$ in medical settings and mean awake ambulatory readings $< 135/85$. This phenomenon, reported in up to 20% of patients with elevated office BP, is important to identify since it carries normal to slightly increased cardiovascular risk and does not require treatment.^{27,28} It is attributed to a conditioned anxiety response. Poor

measurement technique, including rounding of measurements to zero, the presence of a physician or nurse, and even the prior diagnosis of hypertension can also substantially alter office readings. Replacing manual office measurements with an automated device that makes several readings with the patient seated alone in a quiet room has been shown to reduce the “white coat effect.”²⁹ White coat effect, however, is usually considered clinically significant when office SBP/DBPs are >20/10 mm Hg higher than home or ambulatory BP monitoring SBP/DBPs.

Masked Hypertension. **Masked hypertension**, defined as office BP <140/90, but an elevated daytime BP of >135/85 on home or ambulatory testing, is more serious. Untreated adults with masked hypertension, an estimated 10% to 30% of the general population, have increased risk of cardiovascular disease and end-organ damage.^{27,28} Consider home or ambulatory BP monitoring.

Concurrent Arrhythmias. Irregular rhythms produce variations in BP and therefore unreliable measurements. Ignore the effects of an occasional premature contraction. With frequent premature contractions or atrial fibrillation, determine the average of several observations and note that your measurements are approximate. Ambulatory monitoring for 2 to 24 hours is recommended.²²

Detection of an irregularly irregular rhythm suggests atrial fibrillation. For all irregular patterns, obtain an ECG to identify the type of rhythm.

Out-of-Office and Self-Monitoring of Blood Pressure. Self-monitoring of BP refers to the regular measurement of BP by a patient outside the clinic setting. When done at home, it is called **home blood pressure monitoring (HBPM)**. **Ambulatory blood pressure monitoring (ABPM)**, on the other hand, is used to obtain out-of-office BP readings at preset intervals, usually programmed to obtain readings over a period of 24 hours while patients go about their normal daily activities. Although ABPM is generally accepted as the best out-of-office measurement method, HBPM is often a more practical approach in clinical practice (**Box 8-7**).³⁰ Typically, a clinic BP of 140/90 mm Hg (hypertension) corresponds to:

- Home blood pressure: 135/85 mm Hg²⁷

- Ambulatory blood pressure²⁸:
 - 24-hour average: 130/80 mm Hg
 - Daytime (awake) average: 135/85 mm Hg
 - Nighttime (asleep) average: 120/70 mm Hg

Box 8-7. Out-of-Office Methods for Measuring Blood Pressure

Method	Features
Home blood pressure monitoring (HBPM)	<ul style="list-style-type: none"> ■ Accurate automated device applied by patient, easy to use, less expensive than ambulatory monitoring ■ Acceptable alternative if ambulatory monitoring not feasible; more predictive of cardiovascular risk than office measurements²⁷ ■ Requires patient education for accurate technique, repeated measurements (two morning, two evening readings daily for 1 week); nighttime readings not recorded²⁷ ■ Detects <i>white coat hypertension</i>—present in 20%²⁷ ■ Detects <i>masked hypertension</i>—present in 10%²⁷ ■ Sensitivity 85%, specificity 62% compared to ambulatory monitoring³¹
Ambulatory blood pressure monitoring (ABPM)	<ul style="list-style-type: none"> ■ Automated; clinical and research “gold standard” ■ Provides 24-hour average BPs and averages of daytime (awake), nighttime (asleep), systolic, and diastolic blood pressures ■ Shows whether nocturnal BP “dips” (normal) or stays elevated (a cardiovascular disease risk factor) ■ More expensive; may not be covered by insurance

Both ABPM and HBPM typically provide BP estimates that can be helpful for confirmation and management of hypertension (Box 8-8). If you recommend out-of-office blood pressure monitoring, advise patients about how to choose the best upper arm cuff for home use and have it recalibrated. Let them know that wrist and finger monitors are popular but less accurate. SBP increases in more distal arteries, whereas DBP falls, and hydrostatic effects introduce errors due to differences in position relative to the heart.

Patient education about the correct use of home monitors is essential. Make sure patients understand all the steps needed to ensure accurate readings at home, as detailed in this section.

Box 8-8. Corresponding Blood Pressure Values in mm Hg for Clinic, Home, Daytime, Nighttime, and 24-Hour Ambulatory Measurements³²

Clinic	HBPM	Daytime ABPM	Nighttime ABPM	24-Hour ABPM
120/80	120/80	120/80	100/65	115/75
130/80	130/80	130/80	110/65	125/75
140/90	135/85	135/85	120/70	130/80
160/100	145/90	145/90	140/85	145/90

ABPM, ambulatory blood pressure monitoring; HBPM, home blood pressure monitoring.

Source: Whelton PK et al. *Hypertension*. 2018;71(6):1269–1324.

Pulse or Heart Rate and Rhythm.

Examine the arterial pulses, heart rate, and rhythm. The radial pulse is commonly used to assess the heart rate (Fig. 8-6). With the pads of your index and middle fingers, compress the radial artery until a maximal pulsation is detected. If the rhythm is regular and the rate seems normal, count the rate for 30 seconds and multiply by 2. If the rate is unusually fast or slow, count for 60 seconds. The usual range of normal is 60 to 90 to 100 beats/min.³²



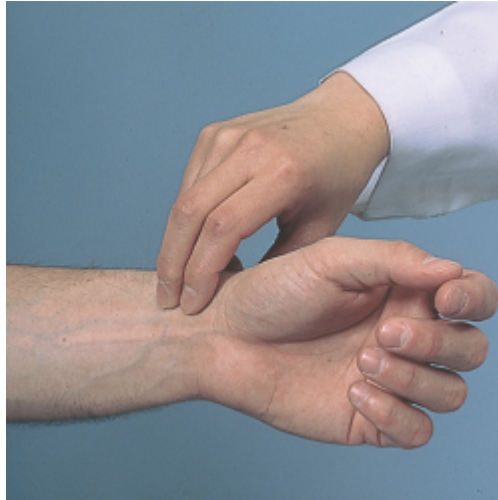

FIGURE 8-6. Palpating the radial pulse.

An elevated resting heart rate is associated with increased risk of cardiovascular disease and mortality.³³

Rhythm. Begin by palpating the radial pulse. Is the rhythm regular or irregular? If there are any irregularities, assess the rhythm at the cardiac apex by listening with your stethoscope. If irregular, try to identify a pattern: (1) Do early beats appear in a basically regular rhythm? (2) Does the irregularity vary consistently with respiration? (3) Is the rhythm totally irregular?

Premature beats of low amplitude may not be transmitted to the peripheral pulses, leading to underestimates of the heart rate.

Always check an ECG to identify the type of rhythm.

See Chapter 16, Cardiovascular System, Table 16-1, Selected Heart Rates and Rhythms, p. 540, and Table 16-2, Selected Irregular Rhythms, p. 541.

Respiratory Rate and Rhythm.

Observe the rate, rhythm, depth, and effort of breathing. Count the number of respirations in 1 minute either by visual inspection or by subtly listening over the patient's trachea with your stethoscope during your examination of the head and neck or chest. Normally, adults take approximately 12 to 20 breaths/min in a quiet, regular pattern. An occasional sigh is normal. Check to see if expiration is prolonged.

A respiration rate under 12 or over 25 breaths/min while resting is considered abnormal.

Prolonged expiration is common in COPD.

Temperature.

Measure the core body temperature. The core body temperature, measured internally, is approximately 37°C (98.6°F) and fluctuates approximately 1°C over the course of the day. It is lowest in the early morning and highest in the afternoon and evening. Women have a wider range of normal temperature than men.³⁴

Fever, or **pyrexia**, refers to an elevated body temperature. **Hyperpyrexia** refers to extreme elevation in temperature, above 41.1°C (106°F), whereas **hypothermia** refers to an abnormally low temperature, below 35°C (95°F) rectally.

Although the research gold standard for core body temperature is the blood temperature in the pulmonary artery, clinical practice relies on noninvasive oral, rectal, axillary, tympanic membrane, and temporal artery measurements.²¹ Tympanic membrane and temporal artery temperatures use infrared thermometry.

Causes of fever include infection, trauma such as surgery or crush injuries, malignancy, drug reactions, and immune disorders such as collagen vascular disease.

- *Oral and rectal temperature* measurements remain common. Oral temperatures are generally *lower* than the core body temperature. They are also *lower* than rectal temperatures by an average of 0.4 to 0.5°C (0.7 to 0.9°F), and *higher* than axillary temperatures by approximately 1°C (1.8°F).
- *Axillary temperatures* take 5 to 10 minutes to register and are considered less accurate than other measurements.
- *Tympanic membrane temperatures* can be more variable than oral or rectal temperatures.

- Studies vary in methodology, but suggest that in adults, *oral and temporal artery temperatures* correlate more closely with the pulmonary artery temperature but are about 0.5°C (0.9°F) lower.^{35–37}

The chief cause of hypothermia is exposure to cold. Other causes include reduced movement as in paralysis, interference with vasoconstriction from sepsis or excess alcohol, starvation, hypothyroidism, and hypoglycemia. Older adults are especially susceptible to hypothermia and also less likely to develop fever.

Oral Temperature. For *oral temperatures*, options include electronic or glass thermometers. Due to breakage and mercury exposure, glass thermometers have largely been replaced by electronic thermometers. If using an *electronic thermometer*, carefully place the disposable cover over the probe and insert the thermometer under the tongue. Position the tip of the thermometer as far back as possible on either side of the frenulum linguae. Ask the patient to close both lips, and then watch closely for the digital readout (Fig. 8-7). An accurate temperature recording usually takes about 10 seconds.



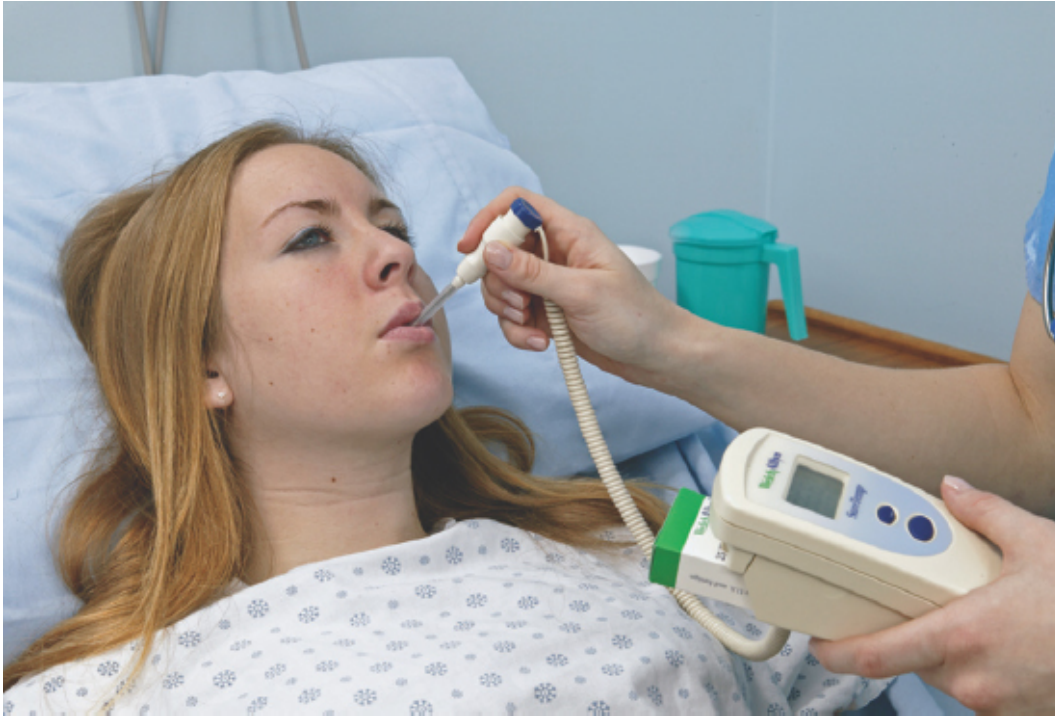

FIGURE 8-7. Taking the oral temperature using an electronic thermometer. (From Taylor C et al. *Fundamentals of Nursing: The Art and Science of Person-Centered Nursing Care*. 8th ed. Wolters Kluwer; 2015:605, [Fig. 24-1-2.](#))

For *glass thermometers*, shake the thermometer down to 35°C (96°F) or below, insert it under the tongue, instruct the patient to close both lips, and wait for 3 to 5 minutes. Then read the thermometer, reinsert it for a minute, and read it again. If the temperature is still rising, repeat this procedure until the reading remains stable. Note that hot or cold liquids, and even smoking, can alter the temperature reading. In these situations, delay taking the temperature for 10 to 15 minutes.

Rectal Temperature. For a *rectal temperature*, ask the patient to lie on one side with the hip flexed. Select a rectal thermometer with a stubby tip, lubricate it, and insert it about 3 cm to 4 cm (1.5 in) into the anal canal, in a direction pointing to the umbilicus. Remove it after 3 minutes, then read. Alternatively, use an electronic thermometer after lubricating the probe cover. Wait about 10 seconds for the digital temperature recording to appear ([Fig. 8-8](#)).

Rapid respiratory rates tend to increase the discrepancy between oral and rectal temperatures. In these situations, rectal

temperatures are more reliable.



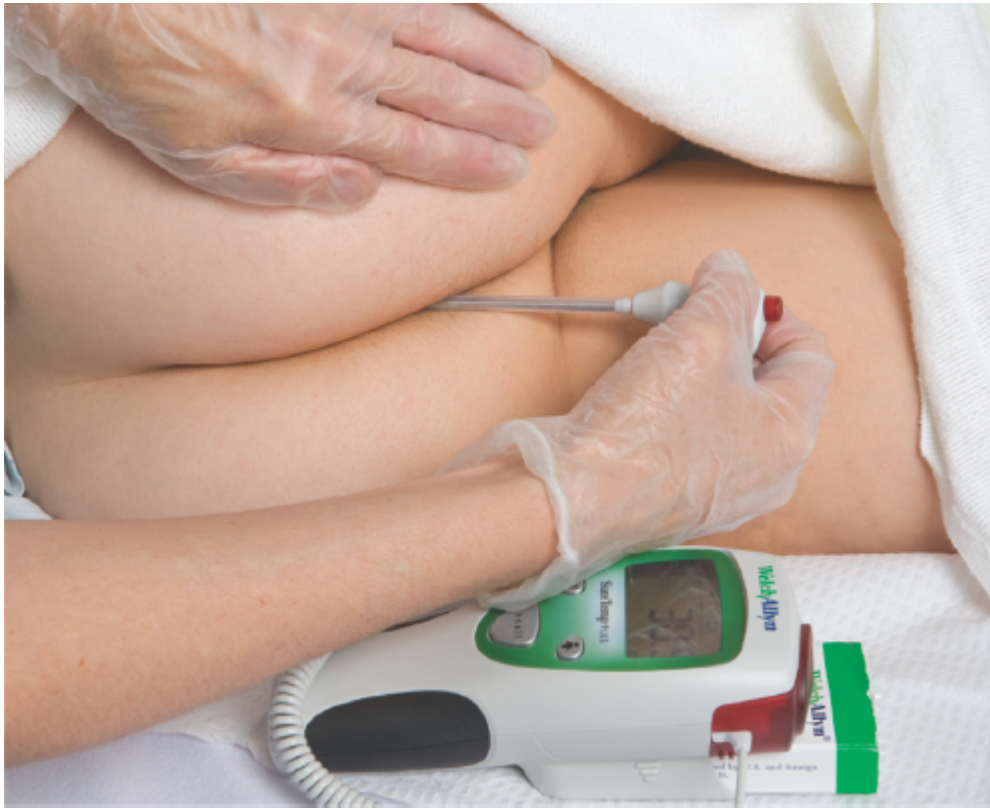

FIGURE 8-8. Taking the rectal temperature using an electronic thermometer. (From Craven RF et al. *Fundamentals of Nursing: Human Health and Function*. 8th ed. Wolters Kluwer; 2017, [Fig. 18-16](#).)

Tympanic Membrane Temperature. The tympanic membrane shares the same blood supply as the hypothalamus, where temperature regulation occurs in the brain. Accurate temperature readings require access to the tympanic membrane. Make sure the external auditory canal is free of cerumen, which can lower temperature readings. Stabilize the patient's head; then gently pull the ear straight back (for children up to age 1) or up and back (for children age 1 and older to adults). Position the probe in the canal so that the infrared beam is aimed at the tympanic membrane, or otherwise the measurement will be invalid. Wait for 2 to 3 seconds until the digital temperature reading appears ([Fig. 8-9](#)).



FIGURE 8-9. Taking the tympanic temperature using a tympanic thermometer. (From Springhouse. *Lippincott's Visual Encyclopedia of Clinical Skills*. Wolters Kluwer Health/Lippincott Williams & Wilkins; 2009:519.)

Temporal Artery Temperature. This method takes advantage of the location of the temporal artery, which branches off the external carotid artery and lies within a millimeter of the skin surface of the forehead, cheek, and behind the earlobes. Place the probe against the center of the forehead, depress the infrared scanning button, and brush the device across the forehead, down the cheek, and behind an earlobe (Fig. 8-10). Read the display, which records the highest measured temperature. Industry information suggests that combined forehead and behind-the-ear contact is more accurate than scanning only the forehead.



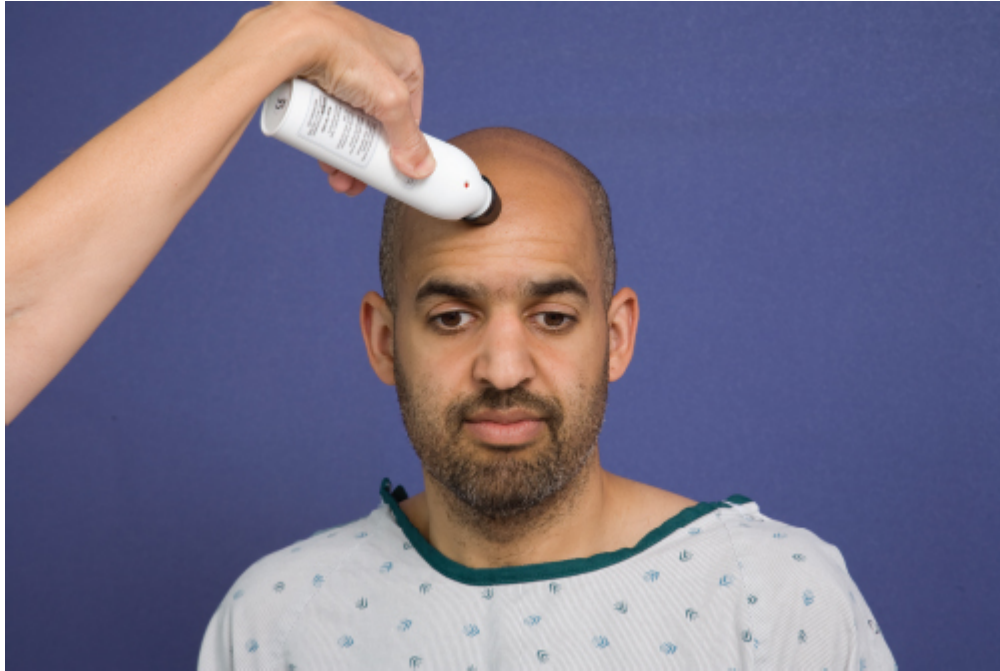

FIGURE 8-10. Taking the temporal temperature using a temporal thermometer. (From Lynn P. Taylor's *Clinical Nursing Skills: A Nursing Process Approach*. 5th ed. Wolters Kluwer; 2019:46, Fig. 2-9.)

Acute and Chronic Pain

The International Association for the Study of Pain defines **pain** as “an unpleasant sensory and emotional experience” associated with tissue damage. The experience of pain is complex and multifactorial. Pain involves sensory, emotional, and cognitive processing but may lack a specific physical etiology.³⁸

Acute pain is “the normal, predicted physiological response to an adverse chemical, thermal, or mechanical stimulus” that typically lasts less than 3 to 6 months and is commonly associated with surgery, trauma, and acute illness.”^{39,40} It may also be a useful and life-sustaining function (protective function). Symptoms can last hours, days, or weeks but gradually resolves as the injured tissues heal.

Chronic pain is defined in several ways: pain not associated with cancer or other medical conditions that persists for more than 3 to 6 months, pain lasting more than 1 month beyond the course of an acute illness or injury, or pain recurring at intervals of months or years.

Types of Pain

Review the summary of types of pain to aid in your diagnosis and management (Box 8-9).

Box 8-9. Types of Pain^{41, 42}

Nociceptive (somatic) pain

- **Nociceptive (somatic) pain** is linked to tissue damage to the skin, musculoskeletal system, or viscera (visceral pain), but the sensory nervous system is intact, as in arthritis or spinal stenosis. It can be acute or chronic. It is mediated by the afferent A-delta and C-nerve fibers of the sensory system. The involved afferent nociceptors can be sensitized by inflammatory mediators and modulated by both psychological processes and neurotransmitters like endorphins, histamines, acetylcholine, serotonin, norepinephrine, and dopamine.
- It is usually described as *dull, pressing, pulling, throbbing, boring, spasmodic, or colicky*.

Neuropathic pain

- **Neuropathic pain** is a direct consequence of a lesion or disease affecting the somatosensory system. Over time, neuropathic pain may become independent of the inciting injury. It may persist even after healing from the initial injury has occurred. Mechanisms postulated to evoke neuropathic pain include central nervous system brain or spinal cord injury from stroke or trauma; peripheral nervous system disorders causing entrapment or pressure on spinal nerves, plexuses, or peripheral nerves; and referred pain syndromes with increased or prolonged pain responses to inciting stimuli. These triggers appear to induce changes in pain signal processing through “neuronal plasticity,” leading to pain that persists beyond healing from the initial injury.
- It is often described as *electric shock-like, stabbing, burning, or “pins and needles.”*

Source: Institute of Medicine. *Relieving Pain in America: A Blueprint for Transforming Prevention, Care, Education, and Research* (2011). Available at <https://www.nap.edu/catalog/13172/relieving-pain-in-america-a-blueprint-for-transforming-prevention-care>. Accessed October 28, 2018.

Assessing Acute and Chronic Pain

Eliciting the Patient's History.

Adopt a multidisciplinary, measurement-based approach to assessing pain, carefully listening to the patient's story, the many features of pain, and contributing factors.^{42,43} Elicit the full history of the patient's pain, tailoring your approach to each patient's unique experience. Ask the patient to describe the pain and how it started. Is it related to a site of injury,

movement, or time of day? What is the quality of the pain—sharp, dull, burning? Ask if the pain radiates or follows a particular pattern. What makes the pain better or worse? Pursue the seven features of pain, as you would with any symptom. Ask the patient to point to the pain because verbal descriptions can be imprecise.

Numerous validated brief screening tools are available for office use.^{42,43}

See Chapter 3, Health History, for discussion of The Seven Attributes of a Symptom, p. 82.

Ask about treatments that the patient has tried, including medications, physical therapy, and alternative medicines. A comprehensive medication history identifies drugs that interact with analgesics and reduce their efficacy.

Explore any comorbid conditions such as arthritis, diabetes, HIV/AIDS, substance abuse, sickle cell disease, or psychiatric disorders. These can have significant effects on the patient's experience of pain.

Chronic pain is the leading cause of disability and impaired performance at work. Inquire about the effects of pain on the patient's daily activities, mood, sleep, work, and sexual activity.

Depressive, somatoform, and anxiety disorders affect the patient's coping strategies and have to be identified in order to effectively treat acute pain, in particular, chronic pain.⁴⁵

Assessing Severity of the Pain.

Use a consistent method to assess pain severity. Three scales are common: the Visual Analog Scale (VAS), the Numeric Rating Scale (NRS), and the Wong-Baker FACES® Pain Rating Scale (Fig. 8-11). The VAS is usually a horizontal line with verbal descriptive anchors at each end to express the extremes of pain. Patients mark the point on the line that best corresponds to their symptom severity. In the NRS, there are numerical ratings from 0 to 10—zero indicates the absence of pain, while 10 represents the most intense pain possible. The patient indicates the number that corresponds to his or her pain intensity. The Wong-Baker FACES® Pain Rating Scale can be used by

children as well as patients with language barriers or cognitive impairment.⁴⁵ Six faces depict different expressions, ranging from happy to extremely upset. Each is assigned a numerical rating between 0 (smiling) and 10 (crying). Patients can point to the picture that best represents the degree and intensity of their pain. The Faces Pain Scale–Revised (FPS-R) by the International Association for the Study of Pain is also commonly used.⁴⁷ Numerous more detailed multidimensional tools like the Brief Pain Inventory and the McGill Pain Questionnaire are also available but take longer to administer.⁴⁶

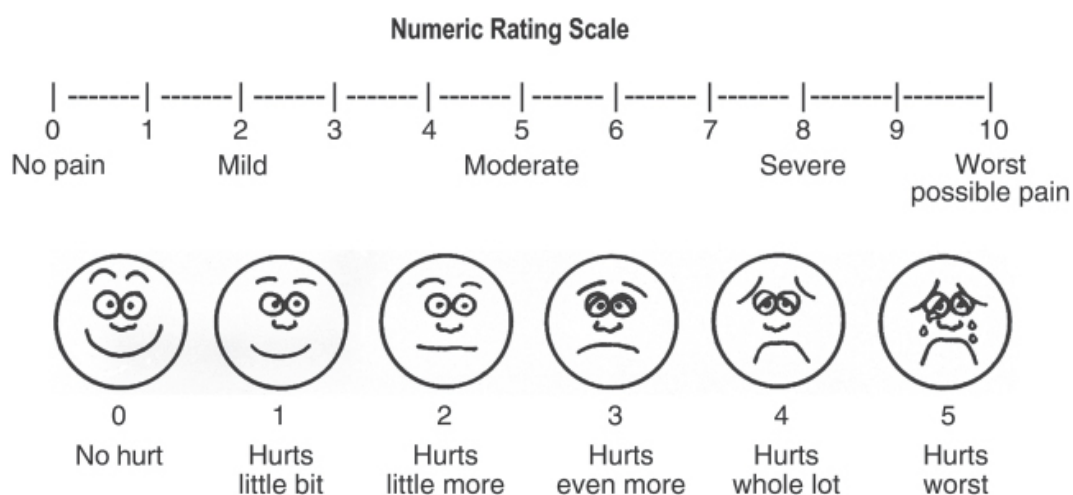

FIGURE 8-11. Numeric Rating Scale (NRS) and the Wong-Baker FACES® Pain Rating Scale. (From King MS, Lipsky MS. *Step-Up to Geriatrics*. Wolters Kluwer; 2017, Fig. 5-5.)

The use of questionnaires, pain diaries, and analogue scales to complement history and physical examination are part of the essential documentation for every pain treatment plan.⁴⁴

Health Disparities in Pain.

Health disparities in pain assessment, treatment, and delivery of care are well documented, ranging from lower use of analgesics in emergency rooms for African American and Hispanic patients to disparities in use of analgesics for cancer, postoperative, and low back pain.⁴² Studies show that clinician stereotypes, language barriers, and unconscious clinician biases in decision making all contribute to these disparities.⁴⁸ Critique your own communication style, seek information and best practice standards, and

improve your techniques of patient education and empowerment as first steps to ensure uniform and effective pain management.

See the IOM report, *Unequal Treatment: Confronting Racial and Ethnic Disparities in Health Care*, 2002.⁴⁹

RECORDING YOUR FINDINGS

Your write-up of the physical examination begins with a general description of the patient's appearance, based on the general survey. Note that initially you may use sentences to describe your findings; later you will use phrases. Choose vivid and graphic adjectives, as if you are painting a picture in words. Avoid clichés such as “well developed,” “well nourished,” or “in no acute distress,” because they are too general to convey the special features of the patient before you. Record the vital signs taken at the time of your examination rather than earlier in the day. (Common abbreviations for blood pressure, heart rate, and respiratory rate are self-explanatory.) The style below contains phrases appropriate for most write-ups.

Recording the General Survey and Vital Signs

“Mrs. Cortez is a young, healthy-appearing woman, well-groomed, fit, and cheerful. Height is 5 ft 4 in; weight, 135 lb; BMI, 24; BP, 120/80, right and left arms; HR, 72 and regular; RR, 16; temperature, 37.5°C.”

OR

“Mr. Robinson is an elderly man who looks pale and chronically ill. He is alert, with good eye contact but unable to speak more than two or three words at a time due to shortness of breath. He has intercostal muscle retraction when breathing and sits upright in bed. He is thin, with diffuse muscle wasting. Height is 6 ft 2 in; weight, 175 lb; BP, 160/95, right arm; HR, 108 and irregular; RR, 32 and labored; temperature, 101.2°F.”

These findings suggest exacerbation of COPD.

HEALTH PROMOTION AND COUNSELING: EVIDENCE AND RECOMMENDATIONS

Important Topics for Health Promotion and Counseling

- Screening for hypertension
- Blood pressure and dietary sodium

Other related topics are addressed in more detail in the following sections:

- Optimal Weight ([Chapter 6](#), Health Maintenance and Screening, p. 173)
- Nutrition and Diet ([Chapter 6](#), Health Maintenance and Screening, p. 174)
- Exercise and Physical Activity ([Chapter 6](#), Health Maintenance and Screening, pp. 173–175)

Screening for Hypertension

Epidemiology.

Hypertension is an important public health problem in the United States. More than one-third of adults age 20 years and older have *hypertension* (SBP ≥ 140 mm Hg or a DBP ≥ 90 mm Hg), representing nearly 90 million people (see [Box 8-6](#), p. 226).⁵⁰ Men and women have a similar prevalence of hypertension; however, prevalence markedly increases with age, ranging from 12% among adults ages 30 to 39, to 37% among adults ages 40 to 59 years, to more than 67% for adults ≥ 60 years of age. Non-Hispanic black adults (42%) have the highest prevalence of hypertension in the United States, followed by whites (28%), Hispanics (26%), and Asians (25%).⁵¹ Data from the 2014 National Health and Nutrition Examination Survey

(NHANES) showed that 84% of U.S. adults with hypertension were aware of their diagnosis and 76% were under treatment, but just 54% had their BP under control. Uncontrolled hypertension is a major risk factor for ischemic heart disease, cerebrovascular disease, congestive heart failure, and chronic kidney disease.⁵⁰ In 2015, hypertension contributed to over 400,000 U.S. deaths and accounted for more cardiovascular deaths than any other modifiable cardiovascular disease risk factor.

- *Primary (essential) hypertension* is the most common cause of hypertension: risk factors include age, genetics, black race, obesity and weight gain, excessive salt intake, physical inactivity, and excessive alcohol use.
- *Secondary hypertension* accounts for <5% of hypertension cases. Causes include obstructive sleep apnea, chronic kidney disease, renal artery stenosis, medications, thyroid disease, parathyroid disease, Cushing syndrome, hyperaldosteronism, pheochromocytoma, and coarctation of the aorta.

Screening.

The U.S. Preventive Services Task Force (USPSTF) has issued a grade A recommendation strongly encouraging annual BP screening of adults aged 40 years and older and those at increased risk for high BP.⁵¹ Determinants of increased risk include having high-normal BPs (130–139/85–89 mm Hg), being overweight or obese, or being African American. Average-risk adults aged 18 to 39 can be screened every 3 to 5 years. The USPSTF has consistently found good-quality evidence that screening provides substantial benefits for reducing cardiovascular disease events. The most important potential harm of screening is overdiagnosis, leading to unnecessary medication. However, the most recent guideline emphasized the importance of generally not beginning pharmacologic treatment until confirming elevated office readings with ABPM or HBPM. Immediate pharmacologic treatment is still recommended for patients with severe hypertension, particularly those with acute end-organ damage. In 2017, the American College of Cardiology (ACC) and American Heart Association (AHA) released a Guideline for the Prevention, Detection, Evaluation, and Management of High Blood Pressure in Adults.³ This guideline recommended obtaining automated BP measurements in the clinic and confirming hypertension with ABPM and

HBPM. The ACC/AHA defined hypertension as SBP >130 mm Hg or DBP >80 mm Hg. Adults with SBP between 120 and 129 mm Hg and DBP <80 mm Hg were classified as having elevated BP. A 1-year reassessment was recommended for adults with normal BP, while those with elevated BP should be reassessed in 3 to 6 months.

Blood Pressure and Dietary Sodium

In 2012, an estimated 67,000 U.S. cardiometabolic deaths (from heart disease, stroke, type 2 diabetes) were attributed to high sodium intake.⁵⁰ While the AHA considers the ideal daily sodium intake to be <1,500 mg,⁵⁰ the Institute of Medicine (IOM) has determined that a daily dietary intake of 2,300 mg of sodium is the acceptable upper intake level for adults.⁵³ However, the average sodium intake among Americans is 3,400 mg/day, and more than 90% of adults exceed the recommended upper intake level.⁵⁴ While reducing sodium intake to 1,500 mg provides better BP control,⁵⁵ the IOM has found no evidence of benefit for overall health outcomes below the 2,300 mg level. A modeling study suggested that a population-wide reduction in daily dietary sodium intake of 1,200 mg could reduce the number of heart attacks in the United States by 54,000 to 99,000 and the number of strokes by 32,000 to 66,000.⁵⁶

Because more than 70% of consumed sodium comes from processed foods, the AHA and the IOM have jointly recommended population-wide salt-reduction measures, including government standards for manufacturers, restaurants, and foodservice operators.^{57,58} Patients should be advised to read the Nutrition Facts panel on food labels closely to help them adhere to the 2,300-mg/day guideline. Following eating plans such as the Dietary Approaches to Stop Hypertension (DASH Diet) or the American Heart Association Healthy Diet, which limit foods high in sodium, saturated fats, sugar, and dairy and encourage vegetable, fruit, and whole grain consumption, can reduce cardiovascular disease risk.^{50,52,55}

See Table 8-1, Patients with Hypertension: Recommended Changes in Diet, p. 238.

**Table 8-1. Patients with Hypertension:
Recommended Changes in Diet^{59–61}**

Dietary Change	Food Source
Increase foods high in potassium	Baked white or sweet potatoes, white beans, beet greens, soybeans, spinach, lentils, kidney beans Yogurt Tomato paste, juice, puree, and sauce Bananas, plantains, many dried fruits, orange juice
Decrease foods high in sodium	Canned foods (soups, tuna fish) Pretzels, potato chips, pizza, pickles, olives Many processed foods (frozen dinners, ketchup, mustard) Batter-fried foods Table salt, including for cooking

REFERENCES

1. Merriam-Webster Dictionary. <https://www.merriam-webster.com/dictionary/constitution>. Accessed October 21, 2018.
2. Cunningham WE, Shapiro MF, Hays RD, et al. Constitutional symptoms and health-related quality of life in patients with symptomatic HIV disease. *Am J Med*. 1998;104(2):129–136.
3. Balachandran JS, Patel SR. In the clinic. Obstructive sleep apnea. *Ann Intern Med*. 2014;161(9):ITC1–15; quiz ITC16.
4. Bray GA, Wilson JF. In the clinic. Obesity. *Ann Intern Med*. 2008;149:ITC4-1–15; quiz ITC4-16.
5. Richmond SJ, Gunadasa S, Bland M, et al. Copper bracelets and magnetic wrist straps for rheumatoid arthritis—analgesic and anti-inflammatory effects: a randomized double-blind placebo controlled crossover trial. *PLoS One*. 2013;8(9):e71529.
6. Heywood W, Patrick K, Smith AM, et al. Who gets tattoos? Demographic and behavioral correlates of ever being tattooed in a representative sample of men and women. *Ann Epidemiol*. 2012;22(1):51–56.
7. Fernández-Dols JM, Russell JA, eds. *Oxford Series in Social Cognition and Social Neuroscience. The Science of Facial Expression*. New York: US: Oxford University Press; 2017.
8. Clarkson DM. Patient weighing: standardisation and measurement. *Nurs Stand*. 2012;26(29):33–37.
9. National Nurses Nutrition Group. *Good Practice Guideline—For Accurate Body Weight Measurement Using Weighing Scales in Adults and Children*. Available at

<http://www.nnng.org.uk/wp-content/uploads/2017/02/Accurate-Body-Weight-Measurement-GPG-Final-draft-Feb17.pdf>. Accessed October 21, 2018.

10. NIHR Southampton Biomedical Research Centre. *Procedure for Measuring Adult Height*. Available at <http://www.uhs.nhs.uk/Media/Southampton-Clinical-Research/Procedures/BRCProcedures/Procedure-for-adult-height.pdf>. Accessed October 21, 2018.
11. National Heart Lung Blood Institute, National Institutes of Health. *Body Mass Index Tables 1 and 2*. Available at http://www.nhlbi.nih.gov/health/educational/lose_wt/BMI/bmi_tbl.htm. Accessed October 21, 2018.
12. National Institutes of Health–National Heart, Lung, and Blood Institute. *Calculate Your Body Mass Index*. Available at http://www.nhlbi.nih.gov/health/educational/lose_wt/BMI/bmicalc.htm. Accessed October 21, 2018.
13. National Institutes of Health and National Heart, Lung, and Blood Institute. *Clinical Guidelines on the Identification, Evaluation, and Treatment of Overweight and Obesity in Adults: The Evidence Report*. NIH Publication 98–4083; June 1998. Available at http://www.nhlbi.nih.gov/guidelines/obesity/ob_gdlns.pdf. Accessed October 30, 2018.
14. James PA, Oparil S, Carter BL, et al. 2014 evidence-based guideline for the management of high blood pressure in adults: report from the panel members appointed to the Eighth Joint National Committee (JNC 8). *JAMA*. 2014;311(5):507–520.
15. O'Brien E, Asmar R, Beilin L, et al. European Society of Hypertension recommendations for conventional, ambulatory, and more blood pressure measurement. *J Hypertens*. 2005;21:821.
16. O'Brien E, Pickering T, Asmar R, et al. Working Group on Blood Pressure Monitoring of the European Society of Hypertension International protocol for validation of blood pressure measuring devices in adults. *Blood Press Monit*. 2002;7(1):3–17.
17. Murray A. In praise of mercury sphygmomanometers: appropriate sphygmomanometer should be selected. *BMJ*. 2001;322(7296):1248–1249.
18. Smith L. New AHA Recommendations for Blood Pressure Measurement. *Am Fam Physician*. 2005;72(7):1391–1398.
19. Buchanan S. *The Accuracy of Alternatives to Mercury Sphygmomanometers*. Available at https://noharm-uscanada.org/sites/default/files/documents-files/827/Accuracy_Alts_Mercury_Sphyg_rev10-09.pdf. Accessed October 21, 2018.
20. Kallioinen N, Hill A, Horswill MS, et al. Sources of inaccuracy in the measurement of adult patients' resting blood pressure in clinical settings: a systematic review. *J Hypertens*. 2017;35(3):421–441.
21. Weber MA, Schiffrin EL, White WB, et al. Clinical practice guidelines for the management of hypertension in the community a statement by the American Society of Hypertension and the International Society of Hypertension. *J Hypertens*. 2014;32(1):3–15.
22. Pickering TG, Hall JE, Appel LJ, et al. Recommendations for blood pressure measurement in humans and experimental animals. Part 1: blood pressure measurement in humans: a statement for professionals from the Subcommittee of Professional and Public Education of the American Heart Association Council on High Blood Pressure Research. *Circulation*. 2005;111(5):697–716.
23. Cavallini MC, Roman MJ, Blank SG, et al. Association of the auscultatory gap with vascular disease in hypertensive patients. *Ann Intern Med*. 1996;124(10):877–883.
24. Freeman R. Clinical practice. Neurogenic orthostatic hypotension. *N Engl J Med*. 2008; 358(6):615–624.

25. Carslon JE. Assessment of orthostatic blood pressure: measurement technique and clinical applications. *South Med J*. 1999;92(2):167–173.
26. Freeman R, Wieling W, Axelrod FB, et al. Consensus statement on the definition of orthostatic hypotension, neurally mediated syncope and the postural tachycardia syndrome *Auton Neurosci*. 2011;161(1–2):46–48.
27. Pickering TG, Miller NH, Ogebege G, et al. Call to action on use and reimbursement for home blood pressure monitoring: Executive Summary. A joint scientific statement from the American Heart Association, American Society of Hypertension, and Preventive Cardiovascular Nurses Association. *Hypertension*. 2008;52(1):1–9.
28. O'Brien E, Parati G, Stergiou G, et al. European Society of Hypertension position paper on ambulatory blood pressure monitoring. *J Hypertens*. 2013;31(9):1731–1768.
29. Myers MG, Godwin M, Dawes M, et al. Conventional versus automated measurement of blood pressure in primary care patients with systolic hypertension: randomised parallel design controlled trial. *BMJ*. 2011;342:d286.
30. Piper MA, Evans CV, Burda BU, et al. Diagnostic and predictive accuracy of blood pressure screening methods with consideration of rescreening intervals: an updated systematic review for the U.S. Preventive Services Task Force. *Ann Intern Med*. 2014;162(3):192.
31. Hodgkinson J, Mant J, Martin U, et al. Relative effectiveness of clinic and home blood pressure monitoring compared with ambulatory blood pressure monitoring in diagnosis of hypertension: systematic review. *BMJ*. 2011;342:d3621.
32. Mason JW, Ramseth DJ, Chanter DO, et al. Electrocardiographic reference ranges derived from 79,743 ambulatory subjects. *J Electrocardiol*. 2007;40(3):228–234.
33. Aladin AI, Whelton SP, Al-Mallah MH, et al. Relation of resting heart rate to risk for all-cause mortality by gender after considering exercise capacity (the Henry Ford Exercise Testing Project). *Am J Cardiol*. 2014;114(11):1701–1706.
34. Sund-Levander M, Forsberg C, Wahren LK. Normal oral, rectal, tympanic and axillary body temperature in adult men and women: a systematic literature review. *Scand J Caring Sci*. 2002;16(2):122–128.
35. Jeffries S, Wetherall M, Young P, et al. A systematic review of the accuracy of peripheral thermometry in estimated core temperatures among febrile critically ill patients. *Crit Care Resusc*. 2011;13(3):194–199.
36. Lawson L, Bridges EJ, Ballou I, et al. Accuracy and precision of noninvasive temperature measurement in adult intensive care patients. *Am J Crit Care*. 2007;16(5):485–496.
37. McCallum L, Higgins D. Measuring body temperature. *Nurs Times*. 2012;108(45):20–22.
38. International Association for the Study of Pain. *IASP Taxonomy*. Updated December 14, 2017. Available at <http://www.iasp-pain.org/Education/Content.aspx?ItemNumber=1698#Pain>. Accessed October 28, 2018.
39. Federation of State Medical Boards of the United States Model guidelines for the use of controlled substances for the treatment of pain, The Federation, Euless, TX, 1998.
40. Zeller JL, Burke AE, Glass RM. JAMA patient page. Acute pain treatment. *JAMA*. 2008;299(1):128.

41. Haanpaa M, Attal N, Backonja M, et al. NeuPSIG guidelines on neuropathic pain assessment. *Pain*. 2011;152(1):14–27.
42. Institute of Medicine. *Relieving Pain in America: A Blueprint for Transforming Prevention, Care, Education, and Research*. (2011). Available at <https://www.nap.edu/catalog/13172/relieving-pain-in-america-a-blueprint-for-transforming-prevention-care>. Accessed October 28, 2018.
43. Washington State Agency Medical Directors' Group. *Interagency Guideline on Opioid Dosing for Chronic Non-Cancer Pain: An Education Aid to Improve Care and Safety With Opioid Treatment*. Olympia, Washington: Washington State Department of Labor and Industries, 2010. Available at <http://www.agencymeddirectors.wa.gov/Files/OpioidGdline.pdf>. Accessed October 28, 2018.
44. European Pain Federation EFIC® Core Curriculum for Medical Students. Available at <http://www.europeanpainfederation.eu/core-curriculum/pain-management-core-curriculum-european-medical-schools>. Accessed October 21, 2018.
45. Keller S, Bann CM, Dodd SL, et al. Validity of the brief pain inventory for use in documenting the outcomes of patients with noncancer pain. *Clin J Pain*. 2004;20(5):309–318.
46. Bieri D, Reeve R, Champion GD, et al. The Faces Pain Scale for the self-assessment of the severity of pain experienced by children: development, initial validation and preliminary investigation for ratio scale properties. *Pain*. 1990;41(2):139–150.
47. International Society for the Study of Pain. *Faces Pain Scale—Revised Home*. Updated September 2014. Available at <http://www.iasp-pain.org/Education/Content.aspx?ItemNumber=1519&navItemNumber=577>. Accessed October 28, 2018.
48. Green CR, Anderson KO, Baker TA, et al. The unequal burden of pain: confronting racial and ethnic disparities in pain. *Pain Med*. 2003;4(3):277–294.
49. Smedley BR, Stith AY, Nelson AR, eds. *Committee on Understanding and Eliminating Racial and Ethnic Disparities in Health Care. Unequal Treatment: Confronting Racial and Ethnic Disparities in Health Care*. Washington, DC: National Academies Press; 2002.
50. Benjamin EJ, Virani SS, Callaway CW, et al. Heart Disease and Stroke Statistics—2018 Update: a report from the American Heart Association. *Circulation*. 2018;137(12):e67–e492.
51. Siu AL; U.S. Preventive Services Task Force. Screening for high blood pressure in adults: U.S. Preventive Services Task Force recommendation statement. *Ann Intern Med*. 2015;163(10):778–786.
52. Whelton PK, Carey RM, Aronow WS, et al. 2017 ACC/AHA/AAPA/ABC/ACPM/AGS/APhA/ASH/ASPC/NMA/PCNA Guideline for the Prevention, Detection, Evaluation, and Management of High Blood Pressure in Adults: Executive Summary: a report of the American College of Cardiology/American Heart Association Task Force on Clinical Practice Guidelines. *Hypertension*. 2018;71(6):1269–1324.
53. IOM (Institute of Medicine). *Sodium Intake in Populations: Assessment of Evidence. Report Brief*. Washington, DC: The National Academies Press; 2013.
54. Jackson SL, King SM, Zhao L, et al. Prevalence of excess sodium intake in the United States—NHANES, 2009–2012. *MMWR Morb Mortal Wkly Rep*. 2016;64(52):1393–1397.
55. Eckel RH, Jakicic JM, Ard JD, et al. 2013 AHA/ACC guideline on lifestyle management to reduce cardiovascular risk: a report of the American College of Cardiology/American Heart Association Task Force on Practice Guidelines. *Circulation*. 2014;129(25 Suppl 2):S76–S99.

56. Bibbins-Domingo K, Chertow GM, Coxson PG, et al. Projected effect of dietary salt reductions on future cardiovascular disease. *N Engl J Med*. 2010;362(7):590–599.
57. Appel LJ, Frohlich ED, Hall JE, et al. The importance of population-wide sodium reduction as a means to prevent cardiovascular disease and stroke: a call to action from the American Heart Association. *Circulation*. 2011;123(10):1138–1143.
58. IOM (Institute of Medicine). *Strategies to Reduce Sodium Intake in the United States*. Washington, DC: The National Academies Press; 2010.
59. U.S. Department of Agriculture and U.S. Department of Health and Human Services. *Dietary Guidelines for Americans, 2010*. Washington, DC: U.S. Government Printing Office; 2010; [ChooseMyPlate.gov](http://www.choosemyplate.gov). Available at <http://www.choosemyplate.gov/index.html>. Accessed November 12, 2018.
60. Office of Dietary Supplements, National Institutes of Health. *Dietary Supplement Fact Sheets: Calcium; Vitamin D*. Available at <http://ods.od.nih.gov/factsheets/list-all>. Accessed November 12, 2018.
61. Ong T, Allen M, Fancher T. [Chapter 15](#). Weight Loss. In: Henderson MC, Tierney LM Jr, Smetana GW, eds. *The Patient History: An Evidence-Based Approach to Differential Diagnosis*. New York: McGraw-Hill; 2012. Available at <http://accessmedicine.mhmedical.com.eresources.mssm.edu/content.aspx?bookid=500§ionid=41026558>. Accessed November 29, 2018.

CHAPTER 9

Cognition, Behavior, and Mental Status

The Bates' suite offers these additional resources to enhance learning and facilitate understanding of this chapter:

- *Bates' Pocket Guide to Physical Examination and History Taking*, 9th edition
- *Bates' Visual Guide to Physical Examination*
- thePoint online resources, for students and instructors:
<http://thepoint.lww.com>

ANATOMY AND PHYSIOLOGY

The anatomic and physiologic origin of psychiatric symptoms is less clearly defined than the origin of symptoms in other major systems in the body. For example, the conduction system of the heart or the process of digestion in the gastrointestinal tract generally has a fairly clear progression of cause and effect, whereas the complexity of the human brain makes narrowing down the source of mental disorder to any one component highly challenging. Through decades of neuroscience research, however, the roles certain brain regions play in mental disorders have been established.

The central nervous system (CNS) is made up of the *brain* and the *spinal cord*. The spinal cord, although crucial for motor and sensory functions, plays less of a role in mental disorder. The brain is further subdivided into: the *cerebrum* (cerebral hemispheres), which is the largest part of the brain and composed of *cortical structures* (frontal, temporal, parietal, and occipital lobes) and *subcortical structures* (fornix, cingulate cortex, basal ganglia, and basal forebrain), the *diencephalon* (made up of the thalamus,

epithalamus, subthalamus, and the hypothalamus), the *cerebellum*, and the *brainstem*, which consists of the midbrain, pons, and the medulla.¹

See the anatomy of the nervous system in greater detail in Chapter 24, Nervous System, Anatomy and Physiology, pp. 841–850.

Deep within the CNS, clusters of neurons, or *nuclei*, organized as *modulatory systems*, synthesize *neurotransmitters* that are crucial for higher-level CNS functions (Box 9-1).²

Box 9-1. Key Neurotransmitters Involved in Mental Disorders²

Neurotransmitter	Location of Synthesis	Regulatory Function
Serotonin	Brainstem: raphe nuclei	Helps regulate mood, arousal, and cognition
Norepinephrine	Brainstem: locus coeruleus	Regulates mood, arousal, attention, and cognition
Dopamine	Brainstem: substantia nigra	Regulates mood, arousal, cognition, and motor control
Acetylcholine	Basal forebrain: basal nucleus of Meynert	Regulate sleep, arousal, and attention

Low levels of serotonin, norepinephrine, and dopamine have been associated with depressive symptoms. Low concentrations of serotonin with high levels of norepinephrine have been associated with anxiety symptoms. Too much dopamine with low concentrations of serotonin in certain areas of the brain lead to symptoms of psychosis and mania. Dementia is notable for low concentration levels of acetylcholine.²

- *Serotonergic* diffuse modulatory systems arise from the *raphe nuclei*. The raphe nuclei are clustered along the midline of the brainstem and project extensively to all levels of the CNS. The nuclei make *serotonin*, a neurotransmitter that helps regulate mood, arousal, and cognition (Fig. 9-1).

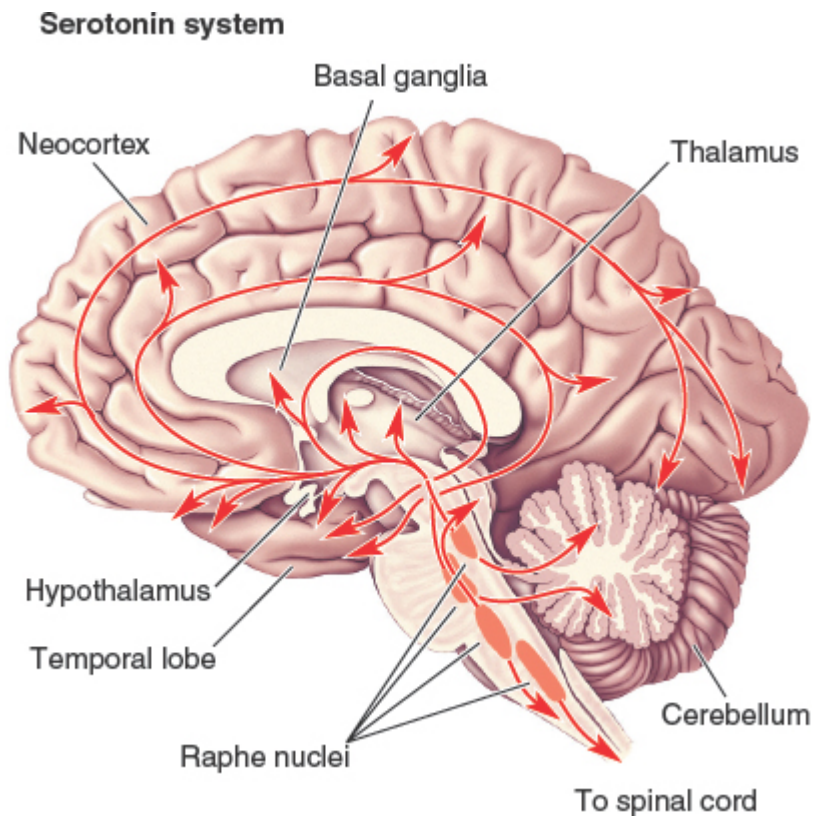

FIGURE 9-1. Serotonin system. (From Bear MF et al. *Neuroscience*. 4th ed. Wolters Kluwer; 2016, [Fig. 15-13](#).)

- *Norepinephrine* diffuse modulatory systems arise from the *locus coeruleus*. The small cluster of locus coeruleus neurons projects axons that innervate vast areas of the CNS, including the spinal cord, cerebellum, thalamus, and cerebral cortex. It makes *norepinephrine*, which regulates mood, arousal, attention, and cognition ([Fig. 9-2](#)).

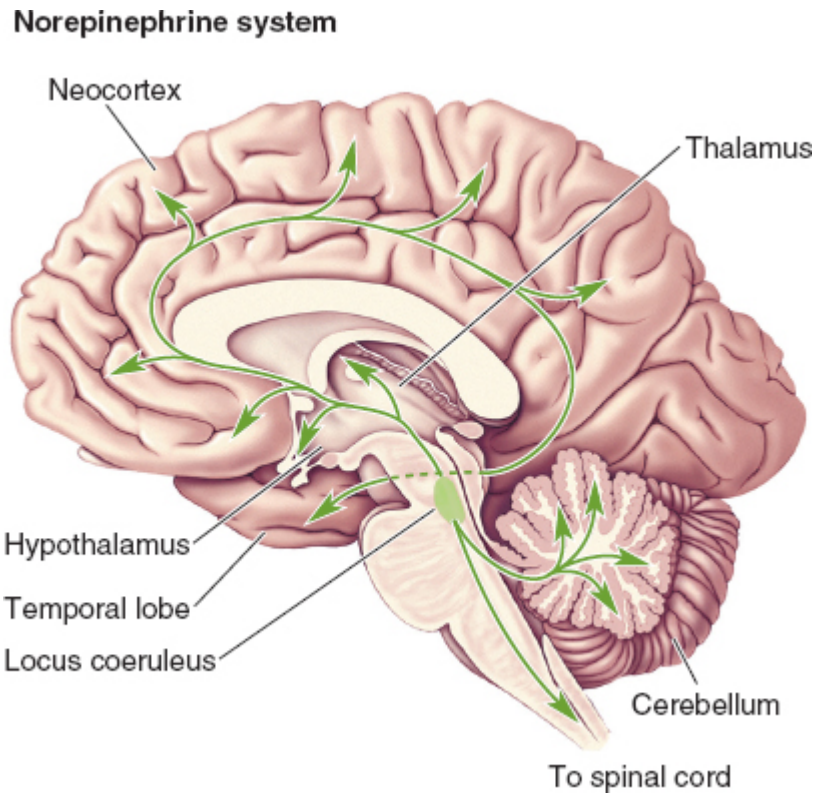

FIGURE 9-2. Norepinephrine system. (From Bear MF et al. *Neuroscience*. 4th ed. Wolters Kluwer; 2016, [Fig. 15-12](#).)

- *Dopaminergic* diffuse modulatory systems arise from the *substantia nigra* and the *ventral tegmental area*, which make *dopamine*, a neurotransmitter that regulates mood, arousal, cognition, and motor control ([Fig. 9-3](#)). The *substantia nigra* and *ventral tegmental area* lie close together in the midbrain. They project to the striatum (caudate nucleus and putamen) and limbic and frontal cortical regions, respectively.

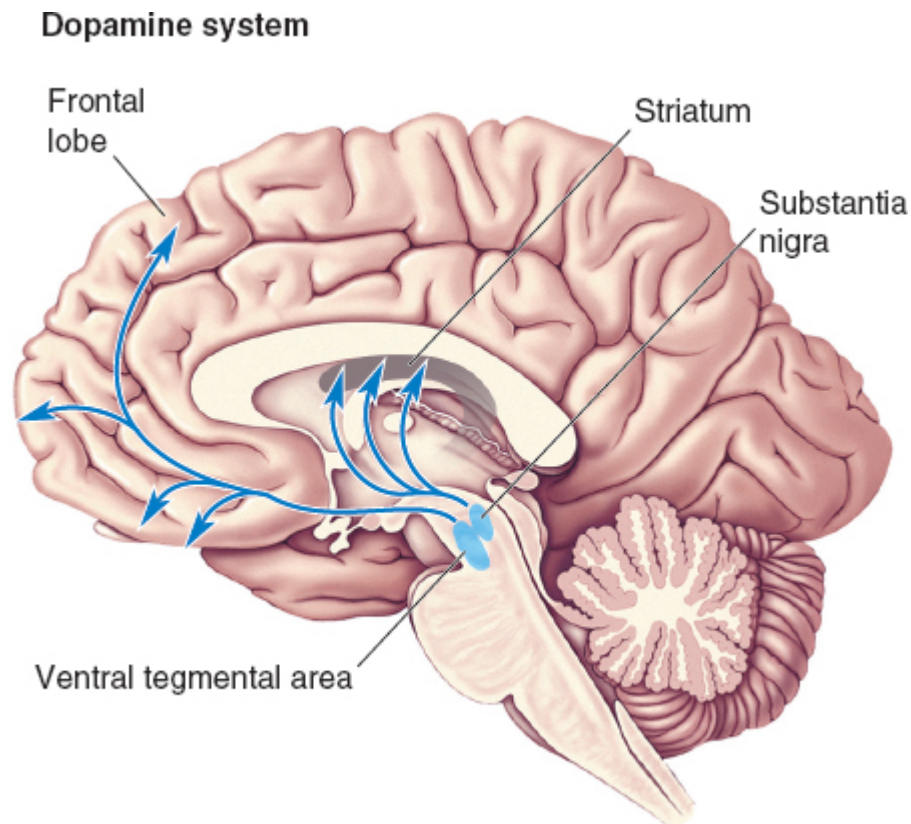

FIGURE 9-3. Dopamine system. (From Bear MF et al. *Neuroscience*. 4th ed. Wolters Kluwer; 2016, [Fig. 15-14](#).)

- *Cholinergic* diffuse modulatory systems arise from the *basal forebrain* and brainstem. The *medial septal nuclei* and *basal nucleus of Meynert* project widely upon the cerebral cortex, including the hippocampus. It is the major center for *acetylcholine* (ACh) production in the CNS. ACh helps regulate sleep, arousal, and attention ([Fig. 9-4](#)).

Acetylcholine system

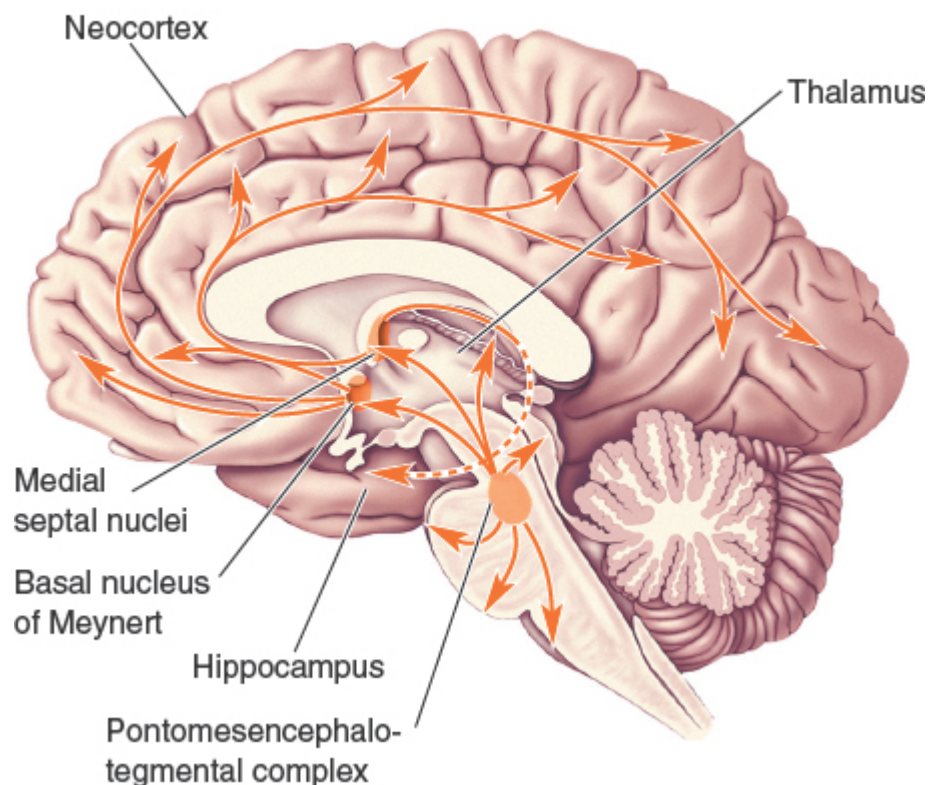

FIGURE 9-4. Acetylcholine system. (From Bear MF et al. *Neuroscience*. 4th ed. Wolters Kluwer; 2016, Fig. 15-1.)

These structures within the CNS are intricately connected to one another through a variety of complex pathways called *circuits* or *networks*.¹ These networks process large amounts of information and carry out coordinated tasks in response. The complexity of these networks makes it difficult to attribute mental disorders and symptoms to any one particular area of the brain. Multiple deficits may occur within the network for illness to develop. The research on these networks is far from comprehensive and continues to evolve.

See discussion of structures, networks, their functions, and roles in psychiatric symptoms and disorders in Tables 9-1 and 9-2, pp. 268–270.

This chapter uses *mental disorder* to denote any condition or syndrome with clinical manifestations characterized by significant impairment in cognition,

emotion regulation, or behavior, measured in terms of deviation from some normative concept and leading to significant distress and/or disability in social, occupational, or other important activities of daily life. This is also the term used in the current *Diagnostic and Statistical Manual of Mental Disorders*, Fifth Edition (*DSM-5*), the diagnostic manual used by psychiatrists and other mental health professionals in the United States.³ However, this nomenclature has inherent issues, and terms such as *mental illness* or *psychiatric illness* may be preferred. In fact, *DSM-5* acknowledges that the term may be misleading since it implies a distinction between mental disorders and physical disorders but continues using “mental disorder” because there is no appropriate substitute to date.

HEALTH HISTORY: GENERAL APPROACH

The prevalence of mental health disorders in U.S. adults in 2016 was 18.3%, affecting 44.7 million people ([Box 9-2](#)).⁴ You are uniquely poised to detect clues to mental disorders and harmful behavior through empathic listening and close observation. Nonetheless, these clues are often missed. They may come as reports from family members of vague or changed behavior. Or, you may notice subtle behavioral changes, difficulty taking medications as prescribed, problems attending to household chores or paying bills, or loss of interest in their usual activities in patients as well as disorientation after surgery or during an acute illness.

Box 9-2. Mental Disorders in Primary Care Settings

- Approximately 20% of primary care outpatients have mental disorders, but 50% to 75% of these illnesses are undetected and untreated.^{8,9}
- Prevalence of mental disorders in primary care settings is roughly as follows^{9–12}:
 - Anxiety—20%
 - Mood disorders including dysthymia, depressive, and bipolar disorders—25%
 - Depression—10%
 - Somatoform disorders—10% to 15%
 - Alcohol and substance abuse—15% to 20%

Mental health disorders also are commonly masked by other clinical conditions, calling for sensitive and careful inquiry. Supplement your

interview with questions in specific areas and pursue a formal mental status examination when indicated. Recognizing a mental disorder is especially important given its significant prevalence and morbidity, the high likelihood that it is treatable, the shortage of clinicians dealing with mental health issues, and the increasing importance of primary care clinicians as the first to encounter the patient's distress.^{5,6} Prompt identification of these problems is crucial because they impact family relationships and work status and may result in possible disability.

Patients with mental disorders also face significant stigma as a result of their diagnosis.⁷ They are often unfairly depicted as weak and responsible for their symptoms, and these prejudices often lead to discrimination at home, in the community, and in the workplace. When discussing a psychiatric diagnosis, it is important to elicit the patient's understanding of the diagnosis. The patient may hold internalized false beliefs about the disorder that are important to address. Reinforcing that psychiatric conditions, like cardiac conditions or pulmonary conditions, are real and treatable is crucial to mitigating damage from stigma.

See Chapter 3, Health History, Changing Paradigms for Understanding Symptoms, pp. 86–87.

Common or Concerning Symptoms

- Anxiety, excessive worrying
- Depressed mood
- Memory problems
- Medically unexplained symptoms

Anxiety, Excessive Worrying

Anxiety disorders include generalized anxiety disorder, social phobia, panic disorder, posttraumatic stress disorder (PTSD), and acute stress disorder.^{13–16} These are among the most common mental disorders, with lifetime prevalence rates as high as 31%, yet the chronic and disabling nature of these conditions is often seriously underestimated.¹⁷

Common risk factors in patients with anxiety and related disorders include family history of anxiety,¹⁶ personal history of anxiety or mood disorder,^{18,19} childhood stressful life events or trauma,^{11,20} being female,^{17,21} chronic medical illness,^{18,22} and behavioral inhibition.^{4,23}

- In a patient with concerns of feeling nervous, uncontrollable worrying, being frightened or “on edge,” try to explore with an open-ended question like, “Can you tell me how things have been going with you recently?” This provides an opportunity for patients to tell you in their own words what is happening (Box 9-3).

Box 9-3. High-Yield Screening Questions for Office Practice: Anxiety^{13–16}

- Over the past 2 weeks, have you been feeling nervous, anxious, or on edge?
 - Over the past 2 weeks, have you been unable to stop or control worrying?
 - Over the past 4 weeks, have you had an anxiety attack—suddenly feeling fear or panic?
-
- Ask about the *nature* of the anxiety. Is it worry, avoidance or obsession?
Worrying that predominates as the nature of the complaint may lead one to suspect a generalized anxiety disorder or panic disorder. Avoidance due to unreasonable fear of situations or activities that could lead to embarrassment (e.g., speaking to people) may point to a possible social anxiety disorder.²⁴
 - Ask “What kinds of things do you worry about or make you feel anxious?” Common responses include family, finances, health, work, and relationships. Obsessions may include thoughts of hurting someone else, sexual thoughts, excessive concern about contamination/germs/disease, and mental rituals (e.g., counting, praying, repeating). Compulsions can manifest as repetitive acts of washing, cleaning, checking (e.g., doors,

locks, appliances), arranging, and repeating (e.g., counting, touching, praying) as well as hoarding, collecting, and saving.

Obsessions which are repeated and unwanted thoughts that could lead to certain actions or habits (compulsions) could signify an obsessive–compulsive disorder.²⁵

- Ask about the *onset* and *duration* of the anxious feeling or worrying. “How long has this feeling of excessive worrying been going on?”

Excessive worry persisting over a 4-week period suggests a possible generalized anxiety disorder.³

- Is this the *first occurrence* or has this been *recurrent*?

Panic disorder often presents with recurrent sudden episodes/spells/attacks of intense fear or discomfort that are unexpected or with intervening periods of living in fear or worrying of having another attack or facing the consequences of the attack.²⁵

- Is the worrying accompanied by *pervasive* thoughts and or behaviors that are *repetitive*? Difficulty sleeping? Feeling physically ill with headaches, stomach troubles, or fatigue?

Obsessive–compulsive disorder is characterized by intrusive thoughts and ritualistic behaviors.

- Explore associations with life events or trauma. Was there an inciting event that preceded this anxious feeling?

Consider posttraumatic stress disorder (PTSD) characterized by reexperiencing, avoidance, persistent negative alterations in cognition and mood, and alterations in arousal and reactivity. Also consider social anxiety disorder marked by anticipatory anxiety in social situations.

- It is important to identify other potential causes of the symptoms, including over-the-counter and prescribed medications, illicit substances, caffeine, alcohol, or other medical and psychiatric comorbidities.

Hyperthyroidism, cardiopulmonary disorders, and traumatic brain injury (TBI) are common comorbid conditions that accompany excessive or uncontrollable anxiety.³

Anxiety is often comorbid with substance use and mood disorders.¹⁷

- Always ask about the *impact* that the symptoms have had on the patient's current life and functioning.

Depressed Mood

Mood disorders with depressive symptoms include major depressive disorder (MDD), persistent depressive disorder (PDD), bipolar disorders, disruptive mood dysregulation disorder (DMDD), and premenstrual dysphoric disorder (PMDD). The 12-month prevalence of MDD in the United States is approximately 7% and causes a significant degree of distress and functional impairment for those afflicted.³

There are numerous risk factors for depression, but the most common include a personal history of a depressive episode, a family history of first-degree family members with depression, personal history of recent stressful life events or significant childhood adversity, chronic and/or disabling medical illness, and female gender.³

Assessing depression can sometimes be difficult as patients may be reluctant to share their symptoms with providers or may not recognize that they are struggling with depression. However, screening for depression is crucial since depression is a treatable risk factor for suicide. Several high-yield questions may help to clarify the presence of depressive symptoms and rule out other potential causes (Box 9-4).

See also Screening for Depression, p. 263.

Box 9-4. High-Yield Screening Questions for Office Practice: Depression

Over the past 2 weeks, have you felt down, depressed, or hopeless?^{8,26,27}

- Over the past 2 weeks, have you felt little interest or pleasure in doing things (anhedonia)?
 - Over the past 2 weeks, have you had trouble falling or staying asleep, or have you been sleeping too much?
 - Over the past 2 weeks, have you been feeling bad about yourself, or that you're a failure or have let your family down?
 - Over the past 2 weeks, have you felt tired or had little energy?
 - Over the past 2 weeks, have you had poor appetite or overeating?
 - Over the past 2 weeks, have you had trouble concentrating on things, such as reading the newspaper or watching television?
 - Over the past 2 weeks, have you been moving or speaking so slowly that other people could have noticed? Or have you been so fidgety or restless that you have been moving a lot more than usual?
 - Over the past 2 weeks, have you had thoughts that you would be better off dead or thoughts of hurting yourself in some way?
-
- As with anxiety, it is important to start out with open-ended questions. “How have you been feeling?” or “How has your mood been?” can be helpful ways to start screening for depression. If the patient is struggling to answer these questions, you can take a more directive approach with, “Please describe your mood recently using three words.”

People who are depressed may respond with moods other than “sad” or “depressed.” Other common responses may include “guilty,” “irritable,” “angry,” or “hopeless.”

Sadness after a recent loss of a loved one is common and expected, and it may be part of normal bereavement rather than depression.

If patients describe their mood as any of the above, it is important to probe further. What do they think has been making them feel this way?

Feeling irritable or angry or sad after a recent stressor may actually be part of an adjustment disorder rather than a depressive disorder, especially in the absence of other depressive symptoms.

If depressive symptoms worsen in sync with a female patient's menstrual cycle, she may have premenstrual dysphoric disorder (PMDD).¹⁷

- Next it is important to understand the *timeline* of their symptoms. How long have they been feeling this way? Do they feel like this most of the day on most days?

Major depressive disorder (MDD) is characterized by at least 2 weeks of depressed/irritable mood, with at least four of the following: anhedonia, insomnia or hypersomnia, decreased self-esteem, low energy, poor concentration or indecision, changes in appetite, feeling slowed or restless, and thoughts of death or suicide.¹⁷

Persistent depressive disorder (PDD) is characterized by depressive/irritable mood lasting for at least 2 years with at least two of the aforementioned depressive symptoms.¹⁷

- It is important to assess whether this is the patient's first presentation with mood symptoms or if such mood symptoms have occurred in the past. Someone with recurrent depressive episodes may have a worse prognosis than someone who is presenting with depressive symptoms for the first time. Ask, "Have you ever felt depressed like this before?" and "Have you ever had times when you felt excited, energetic, talkative, or restless for multiple days in a row and needed very little sleep during this time?"

Bipolar disorders present with both depressive episodes, such as in major depressive disorder (MDD), as well as manic or hypomanic episodes. Symptoms of manic episodes include euphoric/irritable mood, grandiosity, decreased need for sleep, talkativeness, racing thoughts, distractibility, increased goal-directed behavior or agitation, and an increase in reckless pleasure-seeking (having unprotected sex, spending excess money, foolish investments).¹⁷

- Depressive symptoms can be mimicked by medical conditions and substance use. Screening for heart disease, stroke, diabetes, thyroid problems, and alcohol/drug use is crucial to clarifying the diagnosis.

Depression, particularly recurrent/chronic depression, is frequently comorbid with anxiety, personality disorders, and substance use.³

Parkinson disease, traumatic brain injury (TBI), recent myocardial infarction (MI) or stroke, and hypothyroidism may mimic depressive symptoms. Additionally, alcohol use and recent substance use may present in a similar way to depressive symptoms.³

- As with anxiety, assessing the *impact* of depressive symptoms on the patient's life is vital to the overall assessment.

Memory Problems

In the *DSM-5*, *delirium* and *dementia* fall under the new category of *neurocognitive disorders*, based on consultation with expert groups.³ Dementia is classified as a major cognitive disorder; a less severe level of cognitive impairment is now *mild neurocognitive disorder*, which applies to younger individuals with impairment from TBI or HIV infection. The *DSM-5* retains the term *dementia*, however, due to widespread clinical usage. Helpful tables in this chapter provide working definitions of each cognitive domain, with examples of symptoms related to everyday activities and related assessments.

See Table 9-3, Neurocognitive Disorders: Delirium and Dementia, p. 271.

In assessing cognitive impairment, it is always helpful to obtain information from family members or loved ones who know the patient, as the patient may not always be aware of memory problems. Asking questions in a kind, compassionate, and curious way may help patients to discuss any memory problems they have of which they are aware.

- Starting out broadly with “Have you or anyone you know expressed concerns about your memory?”

Patients with milder forms of dementia may be able to acknowledge their forgetfulness. Patients with more severe forms of dementia may be more likely to remember other people worrying about their memory than episodes of forgetfulness.

- If patients or loved ones do confirm forgetfulness, ask about the *onset* and *duration*. “When did you first notice the forgetfulness?” “Did it happen over time, or was it sudden?”

Most other dementias have an insidious (or slowly progressing) onset.

Sudden-onset memory problems are concerning for major vascular neurocognitive disorders, wherein vascular occlusion damages structures important for memory. Rapid-onset memory problems after a head injury should raise suspicion for a major neurocognitive disorder due to TBI.

- If patients or families report slow progression of forgetfulness, you should probe into other problems that may accompany the memory problems. “Have you noticed other concerning changes?” “Have you noticed unusual movements that you couldn’t control?”

If the patient affirms one-sided hand tremor or difficulty starting movements, consider Parkinson disease. In a younger adult patient with unusual limb movements, you should assess the family history for Huntington disease.

“Have you noticed any changes in how you interact with other people?” “Have you noticed any changes in personality?” “Has the patient complained of seeing persons or things that are not there?”

If family members or caregivers have noticed personality changes in the patient, consider frontotemporal dementia. A patient starting to have visual hallucinations may be suffering from Lewy body dementia.

- Assessment of functional impairments due to memory issues should address activities of daily living affecting safety. Is the patient able to eat, bathe, and ambulate independently? If not, how much help is needed? Is the patient able to pay the bills, buy groceries, and clean the house? If not, what does the patient struggle with? Has the patient ever gotten lost or wandered away from home? Has the patient ever left the stove or the oven on? Has the patient ever made a mistake in taking medication?

This information is important because it may change the type of support that the family and the patient need to live their lives safely and comfortably.

See also discussions in Chapter 24, Nervous System, pp. 851–852 and in Chapter 27, Older Adult, pp. 1131–1132.

Patients with Medically Unexplained Symptoms

Physical symptoms account for approximately 50% of office visits. Approximately 25% of these patients may present with persisting and recurrent symptoms that elude assessment and fail to improve.^{28,29} Overall, 30% of these symptoms are considered to be *medically unexplained*. Patients with medically unexplained symptoms fall into heterogeneous groupings ranging from selected impairment to behaviors meeting *DSM-5* criteria for mood and somatic symptom disorders.^{29,30} For example, many patients do not report symptoms of anxiety and depression, the most common mental health disorders in the general population, but focus on physical concerns instead. Roughly one-third of physical symptoms are unexplained. Two-thirds of patients with depression, for example, present with physical complaints, and half report multiple unexplained or somatic symptoms.²⁹ Furthermore, functional syndromes have been shown to “frequently co-occur and share key symptoms and selected objective abnormalities.”³¹ Overlap rates for fibromyalgia and chronic fatigue syndrome in an analysis of 53 studies ranged from 34% to 70%.

See Table 9-4, Somatic Symptoms and Related Disorders, p. 272.

Failure to recognize the admixture of physical symptoms, functional syndromes, and common mental disorders—anxiety, depression, unexplained and somatoform symptoms, and substance abuse—adds to the burden of patient undertreatment and poor quality of life.

PHYSICAL EXAMINATION: GENERAL APPROACH

The assessment of mental health is challenging and complex. Changes in mental health warrant careful evaluation for underlying pathologic and pharmacologic causes. The patient's personality, psychodynamics, family and life experiences, and cultural background all come into play. Amplify your findings from the history and physical examination as you select all or part of the formal mental status examination for further testing. The mental status examination is central to assessment of mental health. It is also a critical element in the assessment of the nervous system and the first segment of the nervous system write-up. Learn to describe the patient's mood, speech, behavior, and cognition and to relate these findings to your examination of the cranial nerves, motor and sensory systems, and reflexes.

See Chapter 24, Nervous System, pp. 859–860 and Recording Your Findings, p. 262.

The format that follows should help structure your observations but is not intended as a rigid step-by-step guide. Be flexible, but thorough. In some situations, however, sequence is important. If the patient's consciousness, attention, comprehension of words, and ability to speak are impaired, assess these deficits promptly. If the patient cannot give a reliable history, testing most of the other mental functions will be difficult and merits an evaluation for acute causes.

TECHNIQUES OF EXAMINATION

Key Components of the Mental Status Examination

- Assess *appearance* and *behavior*, including *level of consciousness* (alert, lethargy, obtundation, stupor, coma), *posture and motor behavior* (relaxed, slumped tense, restless, anxious, fidgeting, agitated, expansive), *dress, grooming, personal hygiene, facial expression* (e.g., anxiety, depression, apathy, anger, elation, immobility), *affect* (appropriate, flat, blunted, labile, inappropriate), and *manner* (e.g., anger, hostility,

suspiciousness, evasiveness, apathy, detached, indifferent, anxious, depressed).

- Assess *speech and language*, including *quantity*, *rate* (fast, slow), *volume* (loud, soft), *articulation* (e.g., clear, nasal), and *fluency* (e.g., hesitancy, inflections, circumlocutions, paraphasia).
- Assess *mood* (e.g., sadness, melancholy, contentment, joy, euphoria, elation, anger, rage, anxiety, worry, detached, indifferent).
- Assess *thoughts* (logic, relevance, organization, coherence) and *perceptions* (illusions, hallucinations).
- Assess *insight* (aware, absent) and *judgment* (appropriate, poor).
- Assess *cognition*, including *orientation*, *attention* (digit span, serial 7s, spelling backward), *memory* (remote, recent, new learning), and *higher cognitive functions* (information and vocabulary, calculations, abstract thinking, constructional ability).

The mental status examination consists of six components: *appearance and behavior*; *speech and language*; *mood*; *thoughts and perceptions*; *insight and judgment*; and *cognitive function*. Each of these components will be discussed in the following sections.

Appearance and Behavior

Integrate the observations you have made throughout the history and physical examination, including the following aspects.

Level of Consciousness.

Is the patient awake and alert? Does the patient understand your questions and respond appropriately and reasonably quickly, or tend to lose track of the topic, grow silent, or even fall asleep? If the patient does not respond to your questions, escalate the stimulus in steps ([Box 9-5](#)).

Posture and Motor Behavior.

Does the patient sit or lie quietly or prefer to walk around? Observe the patient's posture and ability to relax. Note the pace, range, and type of

movement. Are movements voluntary and spontaneous? Are any limbs immobile? Are posture and motor activity affected by topics under discussion, type of activity, or who is in the room?

Look for tense posture, restlessness, and anxious fidgeting; the crying, pacing, and hand-wringing of agitated depression or anxiety; the hopeless slumped posture and slowed movements of depression; the poor eye contact and closed-off body posture of psychosis; the agitated and expansive movements of a manic episode.

Box 9-5. Levels of Consciousness

Level	Patient Response
Alertness	The alert patient has eyes open, looks at you when spoken to in a <i>normal tone of voice</i> , and responds fully and appropriately to stimuli.
Lethargy	The lethargic patient appears drowsy but opens the eyes when spoken to in a <i>loud voice</i> and looks at you, responds to questions, and then falls asleep.
Obtundation	The obtunded patient opens the eyes when <i>tactile</i> stimulus is applied and looks at you but responds to you slowly and is somewhat confused.
Stupor	The stuporous patient arouses only after <i>painful</i> stimuli. Verbal responses are slow or even absent. The patient lapses into an unresponsive state when the stimulus ceases.
Coma	A comatose patient remains unarousable with eyes closed. There is no evident response to inner need or external stimuli.

Dress, Grooming, and Personal Hygiene.

How is the patient dressed? Is the clothing clean and presentable? Is it appropriate for the patient's age and social group? Note the grooming of the patient's hair; nails; teeth; skin; and, if present, facial hair. How do the grooming and hygiene compare with that of peers of comparable age, lifestyle, and socioeconomic group? Compare one side of the body with the other.

Grooming and personal hygiene may deteriorate in depression, schizophrenia, and dementia. Excessive fastidiousness may be seen in obsessive-compulsive disorder (OCD). One-sided

neglect may result from a lesion in the opposite parietal cortex, usually the nondominant side.

Facial Expression.

Observe the face both at rest and during conversation. Watch for changes in expression. Are they appropriate for the topics being discussed? Or is the face relatively immobile throughout?

Note expressions of anxiety, depression, apathy, anger, or elation as well as facial immobility in parkinsonism.

Manner, Affect, and Relationship to People and Things.

Assess the patient's **affect**, or the fluctuating pattern of observable behaviors that expresses subjective feelings or emotions through tone of voice, facial expression, and demeanor. It is the external expression of the inner emotional state. Is it appropriate to the topics being discussed? Or is the affect labile, blunted, or flat? Does it seem exaggerated at certain points? If so, how? Observe the patient's openness, approachability, and reactions to others and the surroundings. Does the patient hear or see things not present or converse with someone who is not there?

Watch for the anger, hostility, suspiciousness, or evasiveness of patients with paranoia; the elation and euphoria of mania; the flat affect and remoteness of schizophrenia; the *apathy* (dulled affect with detachment and indifference) of dementia; and anxiety or depression. Hallucinations occur in schizophrenia, alcohol withdrawal, and systemic toxicity.

Speech and Language

Language is the complex symbolic system for expressing, receiving, and comprehending words; as with consciousness, attention, and memory, language is essential for assessing other mental functions. Throughout the interview, note the following characteristics of the patient's speech.

Quantity.

Is the patient talkative or unusually silent? Are comments spontaneous, or limited to direct questions?

Rate and Volume.

Is speech fast or slow? Is speech loud or soft?

Note the slow speech of depression; the accelerated louder speech of mania.

Articulation of Words.

Are the words clear and distinct? Does the speech have a nasal quality?

Dysarthria refers to defective articulation. **Aphasia** is a disorder of language. **Dysphonia** results from impaired volume, quality, or pitch of the voice. See Chapter 24, Nervous System, Table 24-5, Disorders of Speech, pp. 914–915.

Fluency.

Fluency reflects the rate, flow, and melody of speech and the content and use of words. Watch for abnormalities of spontaneous speech such as:

- Hesitations and gaps in the flow and rhythm of words
- Disturbed inflections, such as a monotone
- **Circumlocutions**, in which phrases or sentences are substituted for a word the person cannot think of, such as “what you write with” for “pen”
- **Paraphasias**, in which words are malformed (“I write with a den”), incorrect (“I write with a bar”), or invented (“I write with a dar”).

If the patient’s speech lacks meaning or fluency, proceed with further testing as outlined in Box 9-6. Check for deficits in vision, hearing, intelligence, and education that may affect responses. A person who can write a correct sentence does not have aphasia.

Box 9-6. Testing for Aphasia

Word Comprehension	Ask the patient to follow a one-stage command, such as “Point to your nose.” Try a two-stage command: “Point to your mouth, then your knee.”
Repetition	Ask the patient to repeat a phrase of one-syllable words (the most difficult repetition task): “No ifs, ands, or buts.”

Naming	Ask the patient to name the parts of a watch.
Reading Comprehension	Ask the patient to read a paragraph aloud.
Writing	Ask the patient to write a sentence.

These questions help identify the type of aphasia. There are two common kinds of aphasia—*expressive*, or **Broca aphasia**, with preserved comprehension with slow, nonfluent speech and *receptive*, or **Wernicke aphasia**, with impaired comprehension with fluent speech. These are compared in [Chapter 24, Nervous System, Table 24-5, Disorders of Speech](#), pp. 916–917.

Mood

Mood is the pervasive and sustained emotion that colors the person’s perception of the world. This term is often confused with affect. Simply, affect is to mood as weather is to climate. [Ask the patient to describe his or her mood, including usual mood level and fluctuations related to life events.](#) “How did you feel about that?” for example, or, more generally, “How is your overall mood?” The reports from family and friends may be of value. For patients who struggle with naming emotions (*alexithymia*), it may be helpful to list some emotions for them to choose from. Moods range from sadness and melancholy; contentment, joy, euphoria, and elation; anger and rage; anxiety and worry; to detachment and indifference.

Has the mood been intense and unchanging, or labile? How long has it lasted? Is it appropriate to the patient’s situation? With depression, have there been episodes of an elevated mood, suggesting a bipolar disorder?

For official diagnostic criteria of depressive and bipolar disorders, see the [DSM-5](#).³

If you suspect depression, assess its severity and any risk of suicide. Ask:

- Do you feel discouraged or depressed?
- How low do you feel?
- What do you see for yourself in the future?

- Have you had thoughts of death?
- Do you ever feel that life isn't worth living? Or that you want to be dead?
- Have you ever thought of killing yourself?
- Have you thought about how or when you would try to kill yourself? Do you have a plan?
- What do you expect is going to happen after you die?

It is your responsibility to ask directly about suicidal thoughts. This may be the only way to uncover suicidal ideation and plans that launch immediate intervention and treatment. Studies show that asking at-risk individuals if they are suicidal does not increase suicides or suicidal thoughts.³²

Thought

Thought Process.

Thought process is the logic, organization, coherence, and relevance of the patient's thought as it leads to selected goals (*how* people think). Assess the the patient's thought processes throughout the interview.

Does speech progress logically toward a goal? Listen for patterns of speech that suggest disorders of thought processes, as outlined in Box 9-7.

Box 9-7. Variations and Abnormalities in Thought Processes³

Blocking	Sudden interruption of speech in midsentence or before the idea is completed, attributed to "losing the thought." Blocking occurs in normal people.
Circumstantiality	The mildest thought disorder, consisting of speech with unnecessary detail, indirection, and delay in reaching the point. Some topics may have a meaningful connection. Many people without mental disorders have circumstantial speech.
Clanging	Speech with choice of words based on sound, rather than meaning, as in rhyming and punning. For example, "Look at my eyes and nose, wise eyes and rosy nose. Two to one, the ayes have it!"
Confabulation	Fabrication of facts or events in response to questions, to fill in the gaps from impaired memory

Derailment (loosening of associations)	Tangential speech with shifting topics that are loosely connected or unrelated. The patient is unaware of the lack of association.
Echolalia	Repetition of the words and phrases of others
Flight of ideas	An almost continuous flow of accelerated speech with abrupt changes from one topic to the next. Changes are based on understandable associations, plays on words, or distracting stimuli, but ideas are not well connected.
Incoherence	Speech that is incomprehensible and illogical, with lack of meaningful connections, abrupt changes in topic, or disordered grammar or word use. Flight of ideas, when severe, may produce incoherence.
Neologisms	Invented or distorted words, or words with new and highly idiosyncratic meanings.
Perseveration	Persistent repetition of words or ideas

Blocking may be striking in schizophrenia.

Circumstantiality occurs in people with obsessions.

Clanging occurs in schizophrenia and manic episodes.

Confabulation is seen in Korsakoff syndrome from alcoholism.

Derailment is seen in schizophrenia, manic episodes, and other psychotic disorders.

Echolalia occurs in manic episodes and schizophrenia.

Flight of ideas is most frequently noted in manic episodes.

Incoherence is seen in severe psychotic disturbances (usually schizophrenia).

Neologisms are observed in schizophrenia, psychotic disorders, and aphasia.

Perseveration occurs in schizophrenia and other psychotic disorders.

Thought Content.

Thought content is *what* the patient thinks about, including level of insight and judgment. To assess thought content, follow the patient's leads and cues rather than asking direct questions. For example, "You mentioned that a

neighbor caused your entire illness. Can you tell me more about that?” Or, in another situation, “What do you think about at times like these?” For more focused inquiries, be tactful and accepting. “When people are upset like this, sometimes they can’t keep certain thoughts out of their minds,” or “. . . things seem unreal. Have you experienced anything like this?” In these ways, explore any of the patterns in [Box 9-8](#).

Box 9-8. Abnormalities of Thought Content³

Anxieties	Apprehensive anticipation of future danger or misfortune accompanied by feelings of worry, distress, and/or somatic symptoms of tension
Compulsions	Repetitive behaviors that the person feels driven to perform in response to an obsession, aimed at preventing or reducing anxiety or a dreaded event or situation; these behaviors are excessive and unrealistically connected to the provoking stimulus
Delusions	False fixed personal beliefs that are not amenable to change in light of conflicting evidence; types of delusions include: <ul style="list-style-type: none"> ▪ <i>persecutory</i> ▪ <i>grandiose</i> ▪ <i>jealous</i> ▪ <i>erotomanic</i>—the belief that another person is in love with the individual ▪ <i>somatic</i>—involves bodily functions or sensations ▪ <i>unspecified</i>—includes delusions of reference without a prominent persecutory or grandiose component, or the belief that external events, objects, or people have a particular and unusual personal significance (e.g., commands from the radio or television)
Depersonalization	Sense that one’s self or identity is different, changed, unreal; lost; or detached from one’s mind or body
Derealization	Sense that the environment is strange, unreal, or remote
Obsessions	Recurrent persistent thoughts, images, or urges experienced as intrusive and unwanted that the person tries to ignore, suppress, or neutralize with other thoughts or actions (e.g., performing a compulsive behavior)
Phobias	Persistent irrational fears accompanied by a compelling desire to avoid the provoking stimulus

Compulsions, obsessions, phobias, and anxieties often occur in anxiety disorders. See the *DSM-5*.³

Delusions and feelings of unreality or depersonalization are often associated with psychotic disorders. For official diagnostic criteria of psychotic disorders, see the *DSM-5*.³

Delusions may also occur in delirium, severe mood disorders, and dementia.

Perceptions

Perceptions are sensory awareness of objects in the environment and their interrelationships (external stimuli). They also refer to internal stimuli such as dreams or hallucinations (Box 9-9). Pursue false perceptions, for example, “When you heard the voice speaking to you, what did it say? How did it make you feel?” Or, “After you’ve been drinking a lot, do you ever see things that aren’t really there?” Or, “Sometimes after major surgery like yours, people hear peculiar or frightening things. Has anything like this happened to you?” In these ways, find out about the following abnormal perceptions.

Box 9-9. Abnormalities of Perception³

Hallucinations	Perception-like experiences that seem real but, unlike illusions, lack actual external stimulation. The person may or may not recognize the experiences as false. Hallucinations may be auditory, visual, olfactory, gustatory, tactile, or somatic. False perceptions associated with dreaming, falling asleep, and awakening are not classified as hallucinations.
Illusions	Misinterpretations of real external stimuli, such as mistaking rustling leaves for the sound of voices.

Hallucinations may occur in delirium, dementia (less commonly), posttraumatic stress disorder, schizophrenia, and substance use.

Illusions may occur in grief reactions, delirium, acute and posttraumatic stress disorders, and schizophrenia.

Insight.

Insight is an awareness that symptoms or disturbed behaviors are normal or abnormal; for example, distinguishing between daydreams and hallucinations that seem real. Some of your first questions to the patient often yield

important information about insight: “What brings you to the hospital?” “What seems to be the trouble?” “What do you think is wrong?” Note whether the patient is aware that a particular mood, thought, or perception is abnormal or part of an illness.

Patients with psychotic disorders often lack insight into their illness. Denial of impairment may accompany some neurologic disorders, particularly disorders affecting the parietal lobe.

Judgment.

Judgment is the process of comparing and evaluating alternatives when deciding on a course of action; it reflects values that may or may not be based on reality and social conventions or norms. Assess judgment by noting the patient’s responses to family situations, jobs, use of money, and interpersonal conflicts. “How do you plan to get help after leaving the hospital?” “How are you going to manage if you lose your job?” “If your husband starts to abuse you again, what will you do?” “Who will take care of your financial affairs while you are in the nursing home?”

Anxiety, mood disorders, intelligence, education, income, and cultural values also influence judgment.

Judgment may be poor in delirium, dementia, intellectual disability, and psychotic states.

Note whether decisions and actions are based on reality or impulse, wish fulfillment, or disordered thought content. What insights and values seem to underlie the patient’s decisions and behavior? Allowing for cultural variations, how do these compare with a comparable mature adult? Because judgment reflects maturity, it may be variable and unpredictable during adolescence.

Cognitive Functions

Cognition refers to the mental processes involved in gaining knowledge and comprehension. Cognitive function includes *orientation*, *attention*, and *memory* (remote, recent, new learning) as well as *higher cognitive functions* such as information and vocabulary, calculations, abstract thinking, and constructional ability.

Orientation.

Orientation is the awareness of personal identity, place, and time, which requires both memory and attention. You can usually assess orientation during the interview. For example, you can ask quite naturally for clarification about specific dates and times, the patient's address and telephone number, the names of family members, or the route to the hospital. At times, direct questions will be needed: "Can you tell me the time now . . . and what day it is?"

Disorientation is common when attention is impaired, as in delirium.

Attention.

Attention is the ability to focus or concentrate over time on a particular stimulus or activity—an inattentive person is easily distractible and may have difficulty giving a history or responding to questions. The following tests of attention are commonly used.

Digit Span. Explain that you would like to test the patient's ability to concentrate, perhaps adding that this can be difficult if the patient is in pain or ill. Recite a series of digits, starting with two at a time and speaking each number clearly at a rate of about one per second. Ask the patient to repeat the numbers back to you. If this repetition is accurate, try a series of three numbers, then four, and so on as long as the patient responds correctly. Jot down the numbers as you say them to ensure your own accuracy. If the patient makes a mistake, try once more with another series of the same length. Stop after a second failure in a single series.

Causes of poor performance include delirium, dementia, intellectual disability, and performance anxiety.

When choosing digits, use street numbers, zip codes, telephone numbers, and other numerical sequences that are familiar to you, but avoid consecutive numbers, easily recognized dates, and sequences that are familiar to the patient.

Now, starting again with a series of two, ask the patient to repeat the numbers to you backward.

Normally, a person should be able to repeat correctly at least five digits forward and four backward.

Serial 7s. Instruct the patient, “Starting from 100, subtract 7, and keep subtracting 7....” Note the effort required and the speed and accuracy of the responses. Writing down the answers helps you keep up with the arithmetic. Normally, a person can complete serial 7s in 1½ minutes, with fewer than four errors. If the patient cannot do serial 7s, try 3s or counting backward.

Poor performance may result from delirium, the late stage of dementia, intellectual disability, anxiety, or depression. Also consider educational level.

Spelling Backward. This can substitute for serial 7s. Say a five-letter word, spell it, for example, W-O-R-L-D, and ask the patient to spell it backward.

Memory.

Memory is the process of registering or recording information, tested by asking for immediate repetition of material, followed by storage or retention of information. *Recent* or *short-term* memory covers minutes, hours, or days; *remote* or *long-term* memory refers to intervals of years.

Remote (Long-Term) Memory. Inquire about important dates such as birthdays or anniversaries, names of schools attended, jobs held, or historical events relevant to the patient’s past.

Remote memory is usually preserved in early stages of dementia but may be impaired in its later stages.

Recent (Short-Term) Memory. This can involve the events of the day. Ask questions with answers you can check against other sources to see if the patient is confabulating or making up facts to compensate for an impaired memory. These might include the day’s weather or appointment time, current medications, or laboratory tests taken during the day.

Recent memory is impaired in dementia and delirium. Amnesic disorders impair memory or new learning ability and reduce social or occupational functioning but lack the global features of

delirium or dementia. Anxiety, depression, and intellectual disability may also impair recent memory.

New Learning Ability.

Give the patient three or four words such as “83, Water Street, and blue,” or “table, flower, green, and hamburger.” Ask the patient to repeat them so that you know that the information has been heard and registered. This step, like digit span, tests registration and immediate recall. Then proceed to other parts of the examination. After 3 to 5 minutes, ask the patient to repeat the words.

Note the accuracy of the response, awareness of whether it is correct, and any tendency to confabulate. Normally, a person should be able to remember the words.

Higher Cognitive Functions

Higher cognitive functions are assessed by vocabulary, fund of information, abstract thinking, calculations, and construction of objects that have two or three dimensions.

Information and Vocabulary.

If observed clinically in the context of cultural and educational background, information and vocabulary provide a rough estimate of the patient’s baseline abilities. Begin assessing fund of knowledge and vocabulary during the interview. Ask about work, hobbies, reading, favorite television programs, or current events. Start with simple questions, then move to more difficult questions. Note the person’s grasp of information, complexity of the ideas, and choice of vocabulary.

Information and vocabulary are relatively unaffected by mental disorders except in severe cases. Testing helps distinguish adults with life-long intellectual impairment (whose information and vocabulary are limited) from those with mild or moderate dementia (whose information and vocabulary are fairly well preserved).

More directly, you can ask about specific facts such as:

- Name of the president, vice president, or governor
- Names of the last four or five presidents
- Names of five large cities in the country

Calculating Ability.

Test the patient's ability to do arithmetical calculations, starting with simple addition ("What is $4 + 3$? . . . $8 + 7$?") and multiplication ("What is 5×6 ? . . . 9×7 ?"). Proceed to more difficult tasks using two-digit numbers (" $15 + 12$ " or " 25×6 ") or longer, written examples.

Poor performance suggests dementia or aphasia but should be measured against the patient's fund of knowledge and level of education.

Alternatively, pose practical functionally important questions, like: "If something costs 78 cents and you give the salesperson 1 dollar, how much change should you get back?"

Abstract Thinking.

Test the capacity to think abstractly in two ways.

Proverbs. Ask the patient what the following proverbs mean:

- A stitch in time saves nine.
- Don't count your chickens before they're hatched.
- The proof of the pudding is in the eating.
- A rolling stone gathers no moss.
- The squeaky wheel gets the grease.

Note the relevance of the answers and their degree of concreteness or abstractness. For example, "You should sew a rip before it gets bigger" is concrete, whereas "Prompt attention to a problem prevents trouble" is abstract. Average patients should give abstract or semiabstract responses.

Concrete responses are common in people with intellectual disability, delirium, or dementia but may also reflect limited education. Patients with schizophrenia may respond concretely or with personal and bizarre interpretations.

Similarities. Ask the patient to tell you how the following are alike:

An orange and an apple A church and a theater

A cat and a mouse A piano and a violin

A child and a dwarf Wood and coal

Note the accuracy and relevance of the answers and their degree of concreteness or abstractness. For example, “A cat and a mouse are both animals” is abstract, “They both have tails” is concrete, and “A cat chases a mouse” is not relevant.

Constructional Ability.

The task here is to copy figures of increasing complexity onto a piece of blank unlined paper. Show each figure one at a time and ask the patient to copy it as well as possible (Figs. 9-5 and 9-6).

With intact vision and motor ability, poor constructional ability suggests dementia or parietal lobe damage. Intellectual disability can also impair performance.



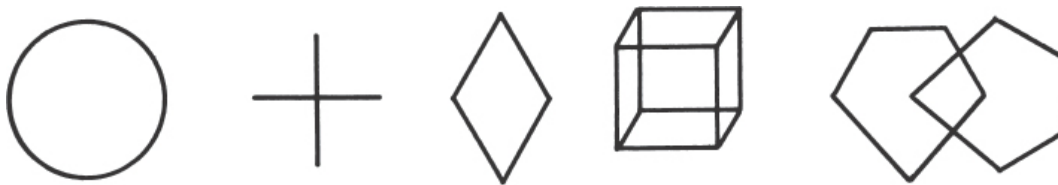

FIGURE 9-5. Ask the patient to copy these figures (starting from the left) on a piece of paper.



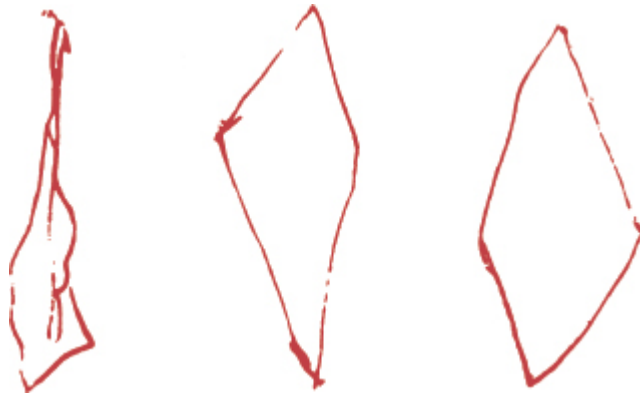

FIGURE 9-6. From left to right: poor, fair, and good attempts of drawn shapes.³³

In another approach, ask the patient to draw a clock face complete with numbers and hands (Figs. 9-7 and 9-8).



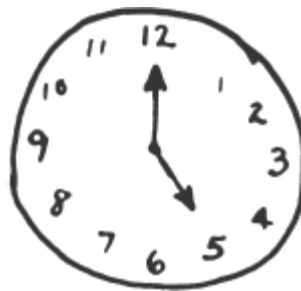

FIGURE 9-7. Patient-drawn clock face, with hands and numbers, rated as excellent.



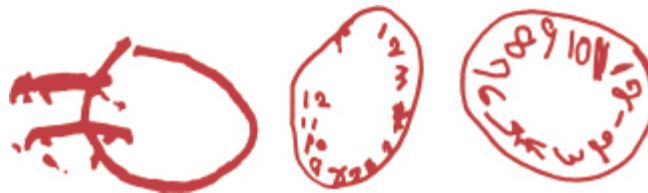

FIGURE 9-8. From left to right: poor, fair, and good attempts of clock face drawings.³³

RECORDING YOUR FINDINGS

Recording Behavior and Mental Status

“Mental Status: The patient is alert, well-groomed, and cheerful. Speech is fluent and words are clear. Thought processes are coherent, insight is good. The patient is oriented to person, place, and time. Serial 7s accurate; recent and remote memory intact. Calculations intact.”

OR

“Mental Status: The patient appears sad and fatigued; clothes are wrinkled. Speech is slow and words are mumbled. Thought processes are coherent, but insight into current life reverses is limited. The patient is oriented to person, place, and time. Digit span, serial 7s, and calculations accurate, but responses delayed. Clock drawing is good.”

These findings suggest depression.

HEALTH PROMOTION AND COUNSELING: EVIDENCE AND RECOMMENDATIONS

Important Topics for Health Promotion and Counseling

- Screening for depression
- Assessing for suicide risk
- Screening for neurocognitive disorders: dementia and delirium
- Screening for substance use disorders, including misuse of alcohol and prescription drugs

For further discussion of substance use disorder, including misuse of alcohol, tobacco and prescription drugs see [Chapter 6](#), Health Maintenance and Screening, pp. 170–172.

Mental health disorders impose a substantial burden of suffering.²³ About 1 in 5 U.S. adults (44.7 million in 2016) experience mental illness in a given year, with about 1 in 25 (10.4 million) experiencing serious mental illness (schizophrenia, major depression, or bipolar disorder). Depression and anxiety are a common cause of hospitalization in the United States, and mental illness is associated with increased risks for chronic medical conditions, decreased life expectancy, disability, substance abuse, and suicide.

See Chapter 3, Health History, pp. 88–89.

Screening for Depression

About 16 million adult Americans, or almost 7%, have major depression, often with coexisting anxiety disorders and substance abuse.³⁴ Depression is nearly twice as common in women as men; postpartum depression affects approximately 13% of mothers.³⁵ Depression frequently accompanies chronic medical illness. High-risk patients may have subtle early signs of depression, including low self-esteem, loss of pleasure in daily activities (anhedonia), sleep disorders, and difficulty concentrating or making decisions. Look carefully for symptoms of depression in vulnerable patients, especially those who are young, female, single, divorced or separated, seriously or chronically ill, bereaved, or have other psychiatric disorders including substance abuse. A personal or family history of depression also places patients at risk.

The U.S. Preventive Services Task Force (USPSTF) made a grade B recommendation in 2016 for depression screening in clinical settings that can provide “accurate diagnosis, effective treatment, and appropriate follow-up.”³⁶ Responding yes to two simple questions about mood and anhedonia has a sensitivity of 83% and a specificity of 92% for detecting major depression and appears to be as effective as using more detailed instruments.³⁷

See Table 9-5, Screening for Depression: Geriatric Depression Scale, p. 273, and Table 9-6, Screening for Depression: Patient Health Questionnaire (PHQ-9), p. 274.

See also discussions of depression in older adults in [Chapter 27, Older Adult](#), pp. 1160–1162 and postpartum depression in [Chapter 26, Pregnant Woman](#), p. 1110.

- “Over the past 2 weeks, have you felt down, depressed, or hopeless?” screens for depressed mood.
- “Over the past 2 weeks, have you felt little interest or pleasure in doing things?” screens for anhedonia.

A single screening question, “Do you often feel sad or depressed?” has a sensitivity of 69% and specificity of 90%. All positive screening tests warrant full diagnostic interviews.

Assessing for Suicide Risk

Suicide ranks as the 10th leading cause of death in the United States, accounting for nearly 45,000 deaths. Annually, there are almost 13 completed suicides per 100,000 population.^{37–39} Suicide is the second leading cause of death among 15- to 24-year-olds. Suicide rates are highest among those ages 45 to 54 years, followed by elderly adults age ≥ 85 years. Men have suicide rates nearly four times higher than women, though women are three times more likely to attempt suicide. Men are most likely to use firearms to commit suicide, while women are most likely to use poison. Overall, suicides in non-Hispanic whites account for about 90% of all suicides, although American Indian/Alaska Native men ages 15 to 24 years have the highest suicide rates of any racial/ethnic group. An estimated 25 attempts are made for each death by suicide, with ratios of 100 to 200 to 1 among young adults. In 2017, 17% of U.S. high school students reported that they had seriously considered attempting suicide in the previous year.⁴⁰

Despite the public health burden of suicide, the USPSTF has concluded that the current evidence is insufficient to assess the balance of benefits and harms of screening for suicide risk in a primary care setting (I statement),⁴¹ but clinicians should be aware of patient clues and risk factors.

Screening for Neurocognitive Disorders

Dementia.

Dementia is “an acquired condition that is characterized by a decline in at least two cognitive domains (e.g., loss of memory, attention, language, or visuospatial or executive functioning) that is severe enough to affect social or occupational functioning.” Affected patients may also exhibit behavioral and psychological symptoms. In the *DSM-5*, dementia is classified as a **major neurocognitive disorder**.^{3,42} The major dementia syndromes include Alzheimer disease (AD), vascular dementia, frontotemporal dementia, dementia with Lewy bodies, Parkinson disease with dementia, and dementia of mixed etiology. AD, the predominant form, affects 10% of Americans over age 65 years, or roughly 5.5 million people; almost two thirds are women.⁴³ By 2050, nearly 14 million Americans are expected to have AD. Risk factors include advancing age, family history, and the gene mutation apolipoprotein (APOE) ϵ 4. Risk of AD more than doubles in first-degree relatives. Risk doubles in the presence of one APOE ϵ 4 allele and increases fivefold or more in the presence of two alleles, although only 2% of the population carries these genes.⁴⁴

The diagnosis of AD is challenging: The mechanisms of disease are still under intense investigation, and the absence of a consistent and uniformly applied definition of disease hampers investigation of risk factors. A 2010 NIH review concluded “currently, no evidence of even moderate scientific quality exists to support the association of any modifiable factor . . . with reduced risk for Alzheimer disease.”⁴⁵ The need to exclude delirium and depression as explanations for changes in cognition and function can further complicate diagnosing AD.^{46,47} [Box 9-10](#) highlights distinguishing features between age-related cognitive decline, mild cognitive impairment, and AD.

The *Mini-Mental State Examination* is the best-known screening test for dementia but is now copyrighted for commercial use, so is less accessible. Recommended screening tests now include the Mini-Cog and the Montreal Cognitive Assessment (MoCA) found in [Tables 9-6](#) and [9-7](#). The *Mini-Cog* has a sensitivity and specificity in some studies as high as 91% and 86%, respectively, and is shorter to administer—about 3 minutes.^{42,48,49} The *MoCA* has comparable sensitivity and specificity, 91% and 81% in recent studies, and takes 10 minutes to administer.^{50–53} However, the USPSTF issued a grade I recommendation on screening for cognitive impairment because it

found insufficient evidence regarding whether pharmacologic or nonpharmacologic interventions could benefit patients with mild to moderate cognitive impairment.⁴²

See Table 9-4, Neurocognitive Disorders: Delirium and Dementia, p. 272, Table 9-7, Screening for Dementia: The Mini-Cog, p. 276, and Table 9-8, Screening for Dementia: Montreal Cognitive Assessment (MoCA), p. 277.

Box 9-10. The Spectrum of Cognitive Decline

Age-related Cognitive Decline

- This diagnosis is suggested by mild forgetfulness, difficulty remembering names, and mildly reduced concentration.
- Such symptoms are sporadic and do not affect daily function.

Mild Cognitive Impairment (MCI)

- *Daily function is preserved*, but there is evidence of modest *cognitive decline in one or more cognitive domains* (complex attention, executive function, learning and memory, language, perceptual-motor, or social cognition) based on objective tasks, as reported by the patient, an informant, or the clinician or on clinical testing.^{3,54,55}
- *Alertness and attention are preserved* (unlike delirium).
- Other dementias are unlikely (see below).
- AD develops at a higher frequency in MCI patients, progressing to AD at a reported rate of 6% to 15% per year.^{56,57}

Alzheimer Disease

- *Probable AD*, based on *DSM-5* criteria, consists of evidence of a causative genetic mutation from family history or genetic testing, or the presence of *cognitive decline in two or more cognitive domains, with all three of the following features*: (1) clear evidence of a decline in memory and learning and at least one other cognitive domain (see above); (2) steady progressive decline in cognition without extended plateaus; and (3) no evidence of mixed etiology from other neurodegenerative, cerebrovascular, mental, or systemic disease.³
- *Possible AD* is diagnosed when the patient meets all three criteria by evidence from genetic testing or when family history is absent.
- *Alertness and attention are preserved*.
- Other dementias are unlikely (see below).
- Memory difficulties may take the form of repeating questions, losing objects, or confusion when performing tasks such as shopping. Later stages include impaired judgment and disorientation progressing to aphasia, apraxia, left–right confusion, and ultimately, dependence of instrumental activities of daily living. Psychosis and agitation may also occur.
- The differentiation of dementia from MCI rests on the determination of whether or not there is significant interference in the ability to function at work or in usual daily

activities.⁵⁸

Other Dementias^{46,56}

- *Vascular dementia* is suggested by vascular risk factors or cerebrovascular disease associated with cognitive impairment. Stepwise decline, especially in executive function, should correlate with the onset of a cerebrovascular event, but consider this dementia even if just risk factors are present. At times, there are gait changes and focal findings.
- *Lewy body disease* is suggested by evidence of parkinsonism. Visual hallucinations, delusions, and gait disorder may be early clues. At times, there are extrapyramidal symptoms, fluctuating mental status, and sensitivity to antipsychotic medications.
- *Frontotemporal dementia* is suggested by prominent behavioral or language disorders, at times with personality changes including impulsivity, aggression, and apathy. At times, there is excessive eating and drinking. There is relative preservation of memory and visual-spatial skills. Onset may occur before age 60 years.

See Table 9-7, Screening for Dementia: The Mini-Cog, p. 276, and Table 9-8, Screening for Dementia: The Montreal Cognitive Assessment (MoCA), p. 277.

Delirium.

Delirium, a multifactorial syndrome, is an acute confusional state marked by sudden onset; fluctuating course; inattention; and, at times, changing levels of consciousness. Risk for developing delirium depends on both predisposing conditions that increase susceptibility and the immediate precipitating factors. Delirium is common in hospitalized general medical patients; rates are even higher following major elective surgeries. Intensive care unit admissions are associated with a high incidence of delirium regardless of age. Even though delirium is associated with poor patient outcomes, more than 50% of cases are undetected.

The Confusion Assessment Method (CAM) (Box 9-11) is recommended for screening at-risk patients. The CAM instrument can quickly and accurately detect delirium at the bedside.⁵⁹ The National Institutes of Health (NIH) have issued guidelines for preventing delirium that emphasize multicomponent interventions by interdisciplinary teams targeting key clinical precipitants.⁶⁰

Box 9-11. The Confusion Assessment Method (CAM) Diagnostic Algorithm⁵⁹

Diagnosing delirium requires features 1 and 2 and either 3 or 4.

1. Acute change in mental status and fluctuating course:
Is there evidence of an acute change in cognition from baseline?
Does the abnormal behavior fluctuate during the day?
2. Inattention:
Does the patient have difficulty focusing attention?
3. Disorganized thinking:
Does the patient have rambling or irrelevant conversations, unclear or illogical flow of ideas, or unpredictable switching from subject to subject?
4. Abnormal level of consciousness:
Is the patient anything besides alert—hyperalert, lethargic, stuporous, or comatose?

Screening for Substance Use Disorders, Including Misuse of Alcohol and Prescription and Illicit Drugs

The harmful interactions between mental disorders and substance use disorders also present a major public health problem. The 2017 National Survey on Drug Use and Health estimated that 24.5% of the U.S. population ages 12 years or older (66.6 million people) reported binge drinking, and about 6% reported heavy drinking.⁴ Over 30 million Americans (11.2% of the population) reported using an illicit drug during the month before the survey, including nearly 26 million marijuana users, 2.2 million cocaine users, and 6.0 million misusers of psychotherapeutic drugs. Nearly 20 million persons ages 12 years or older were classified as having a substance use disorder based on *DSM-IV* criteria.³ Only about 2.5 million of these individuals received treatment at a specialty facility for an illicit drug or alcohol problem. Rates of drug overdose deaths continue to increase, driven by illicitly manufactured synthetic opioids such as fentanyl, and are highest among whites and American Indian/Alaska Natives.⁶¹

Every patient should be asked about alcohol use, substance abuse, and misuse of prescription drugs. The USPSTF has given a grade B recommendation to screening adults ages 18 years and older, including pregnant women, for alcohol misuse and for providing brief behavioral counseling interventions for those engaging in risky or hazardous drinking.⁶² However, they concluded that the evidence was insufficient (grade I) to recommend screening and behavioral counseling interventions for adolescents age 12 to 17 years. The USPSTF has similarly issued a grade I recommendation for screening for implementing primary care-based

behavioral interventions targeting illicit drug use in children and adolescents.⁶³

See discussion of screening tools in Chapter 6, Health Maintenance and Screening, pp. 176–177.

Table 9-1. Central Nervous System Structures and Mental Disorders

Structure	Roles	Clinical Dysfunction	Manifestations	of
Cortical Structures				
Parietal lobe	Involved in visuospatial sense, attention, and movement. ^{1,64}	Deficits in parietal lobe function have been associated with attention-deficit/hyperactivity disorder (ADHD), obsessive–compulsive disorder (OCD), and schizophrenia. ^{65–68}		
Temporal lobe: primary auditory cortex	Responsible for auditory processing.	In schizophrenia, the primary auditory cortex activates even in the absence of sound, which often result in the experience of <i>auditory hallucinations</i> . ^{68,69}		
Temporal lobe: hippocampus	Critical to memory and learning. ^{70–72} There is also high concentrations of cortisol receptors in the hippocampus.	Hippocampus dysfunction may contribute to cognitive impairment in Alzheimer disease (AD) and schizophrenia. ^{73,74} Major depressive disorder (MDD) and posttraumatic stress disorder (PTSD) both cause significant increases of cortisol, which may cause memory and cognitive problems seen in these disorders. ^{75–78} Hippocampus dysfunction is also thought to contribute to anxiety symptoms. ⁷²		
Temporal lobe: amygdala	Involved in the cortical processes that cause emotions. The fight-or-flight response, or fear response, is	In people with posttraumatic stress disorder (PTSD), the amygdala is often hyperactivated and cannot be easily turned off. ⁷⁸ People with PTSD often		

	activated through the amygdala.	startle easily and struggle with anxiety or panic. Excess amygdala activity is also seen in people with bipolar disorder, which is thought to contribute to irritability and labile mood. ⁷⁹
Frontal lobe	Vital to executive function (which includes memory, cognition, behavioral control, and attention) and emotions.	Dysfunction has been associated with most mental disorders, including bipolar disorder, schizophrenia, attention-deficit/hyperactivity disorder, major depressive disorder (MDD), obsessive-compulsive disorder (OCD), posttraumatic stress disorder (PTSD), and AD. ^{80–92}
Subcortical Structures		
Cingulate cortex	Manages attention, emotion, and memory. ^{81,90–98}	Dysfunction in people with attention-deficit/hyperactivity disorder (ADHD), obsessive-compulsive disorder (OCD), generalized anxiety disorder (GAD), major depressive disorder (MDD), and schizophrenia. ^{93,94,99–104}
Basal Forebrain		
Nucleus basalis of Meynert	Major center for acetylcholine production in the CNS which helps to regulate sleep, arousal, and attention. ¹⁰⁵	Contributes to cognitive deficits in neurocognitive disorders
Nucleus accumbens	Vital to the functioning of the reward pathway. ⁷⁷	Excess activation is commonly seen in addiction. ¹⁰⁶
Basal ganglia	Works with the nucleus accumbens to control reward.	Dysfunction seen in addiction, ^{77,106} obsessive-compulsive disorder (OCD), major depressive disorder (MDD), attention-deficit/hyperactivity disorder (ADHD), schizophrenia, and bipolar disorder. ^{77,107–109}
Epithalamus: pineal gland	Produces melatonin, which regulates sleep. ¹	Contributes to sleep disturbances in major depressive disorder (MDD), obsessive-compulsive disorder (OCD), posttraumatic stress disorder (PTSD), and AD. ^{81–92}
Epithalamus: habenula	Helps regulate reproductive behavior, pain, nutrition, sleep,	Increased activity in the habenula can cause anhedonia in depression. ¹¹²

	stress, and learning. ^{110,111}	Decreased habenula activity is associated with psychosis and addiction. ¹¹³
Hypothalamus	Periods of increased stress are associated with increased activity of the hypothalamic–pituitary–adrenal axis and increased release of corticotropin-releasing factor, which causes cortisol (a steroid hormone) release.	Increased cortisol can cause depressive symptoms. ¹¹⁴
Mammillary bodies	Crucial in memory	Damage to the mammillary bodies is seen in vitamin B ₁ (thiamine) deficiency in people with alcohol use disorder. This may lead to Wernicke–Korsakoff syndrome, a condition characterized by severe memory impairment. ¹
Cerebellum	Regulates motor coordination and motor learning	Alcohol use impairs cerebellar function, which can cause <i>ataxia</i> , or a loss of motor coordination. ¹¹⁵

Note: Based on current research, the occipital lobe does not significantly play a role in mental disorders as do other cortical and subcortical structures.

Table 9-2. Neurocircuitry of Mental Disorders

System/Network	CNS Structures Involved	Role When Activated	Mental Disorder
Limbic system	Hippocampus, amygdala, fornix, hypothalamus, thalamus, mammillary bodies, frontal lobes, temporal lobes, and cingulate gyrus	Responsible for experience of emotion as well as empathy ^{1,116,117}	Dysfunction seen in the vast majority of mental disorders, including but not limited to schizophrenia, major depressive disorder (MDD), bipolar disorder, anxiety, and posttraumatic stress disorder (PTSD) ^{118–122}
Fear network	Thalamus,		Dysfunction seen in

(subdivision of the limbic system)	frontal lobes, and amygdala		anxiety, posttraumatic stress disorder (PTSD), and bipolar disorder ^{78,79}
Attention network	Frontal lobes and parietal lobes	Responsible for controlling attention	Dysfunction seen in persons with attention-deficit/hyperactivity disorder (ADHD) ⁶⁷
Salience network	Connections between the amygdala, basal ganglia, temporal lobes, and the cingulate cortex	Involved in monitoring internal states (homeostasis, emotion, pain) and external states (body position, environment); activity here has been associated with self-awareness, social behavior, and communication	Dysfunction associated with schizophrenia, mood disorder, anxiety, dementia, and substance use ^{123,124}
Reward network	Composed of the amygdala, hippocampus, frontal lobes, cingulate cortex, brainstem, basal forebrain, and basal ganglia	Causes a pleasurable feeling of reward and contributes to the learning	Dysfunction occurs in addiction and attention-deficit/hyperactivity disorder (ADHD) ^{1,67}
Default mode network	Frontal lobes, cingulate cortex, parietal lobes, and temporal lobes	Involved in rest and internal awareness	Dysfunction seen in schizophrenia and major depressive disorder (MDD), leading to delusions and negative thoughts, respectively ¹²⁵
Executive network	Frontal lobes and cingulate cortex	Responsible for memory and planning	Dysfunction has been associated with numerous mental disorders, including posttraumatic stress disorder (PTSD), major depressive disorder (MDD), and schizophrenia ¹²⁶

Table 9-3. Neurocognitive Disorders: Delirium and Dementia

Delirium and dementia are common and important disorders that affect multiple aspects of mental status. Both have many possible causes. Some clinical features of these two conditions and their effects on mental status are compared below. A delirium may be superimposed on dementia.

	Delirium	Dementia
Clinical Features		
Onset	Acute	Insidious
Course	Fluctuating, with lucid intervals; worse at night	Slowly progressive
Duration	Hours to weeks	Months to years
Sleep/Wake Cycle	Always disrupted	Sleep fragmented
General Clinical Illness or Drug Toxicity	Either or both present	Often absent, especially in Alzheimer disease
Mental Status		
Level of Consciousness	Disturbed. Person less alert to clearly aware of the environment and less able to focus, sustain, or shift attention	Usually normal until late in the course of the illness
Behavior	Activity often abnormally decreased (somnolence) or increased (agitation, hypervigilance)	Normal to slow; may become inappropriate
Speech	May be hesitant, slow or rapid, incoherent	Difficulty in finding words, aphasia
Mood	Fluctuating, labile, from fearful or irritable to normal or depressed	Often flat, depressed
Thought Processes	Disorganized, may be incoherent	Impoverished. Speech gives little information
Thought	Delusions common, often transient	Delusions may occur

Content		
Perceptions	Illusions, hallucinations, most often visual	Hallucinations may occur
Judgment	Impaired, often to a varying degree	Increasingly impaired over the course of the illness
Orientation	Usually disoriented, especially for time. A known place may seem unfamiliar.	Fairly well maintained, but becomes impaired in the later stages of illness
Attention	Fluctuates, with inattention. Person easily distracted, unable to concentrate on selected tasks	Usually unaffected until late in the illness
Memory	Immediate and recent memory impaired	Recent memory and new learning especially impaired
Examples of Cause	Delirium tremens (due to withdrawal from alcohol) Uremia Acute hepatic failure Acute cerebral vasculitis Atropine poisoning	<i>Reversible:</i> Vitamin B ₁₂ deficiency, thyroid disorders <i>Irreversible:</i> Alzheimer disease, vascular dementia (from multiple infarcts), dementia due to head trauma

Table 9-4. Somatic Symptom and Related Disorders

Type of Disorder	Diagnostic Features
Somatic symptom disorder	Somatic symptoms are either very distressing or result in significant disruption of functioning, as well as excessive and disproportionate thoughts, feelings, and behaviors related to those symptoms. Symptoms should be specific if with predominant pain.
Illness anxiety disorder	Preoccupation with having or acquiring a serious illness where somatic symptoms, if present, are only mild in intensity
Conversion disorder	Syndrome of symptoms of deficits mimicking neurologic or medical illness in which psychological factors are judged to be of etiologic importance
Psychological factors affecting other	Presence of one or more clinically significant psychological or behavioral factors that adversely affect a medical condition by increasing the risk for suffering, death, or disability

medical
conditions

Factitious
disorder

Falsification of physical or psychological signs or symptoms, or induction of injury or disease, associated with identified deception. The individual presents himself or herself as ill, impaired, or injured even in the absence of external rewards.

**Other
Related
Disorders or
Behaviors**

Body
dysmorphic
disorder

Preoccupation with one or more perceived defects or flaws in physical appearance that are not observable or appear only slight to others.

Dissociative
disorder

Disruption of and/or discontinuity in the normal integration of consciousness, memory, identity, emotion, perception, body representation, motor control, and behavior.

Table 9-5. Screening for Depression: The Geriatric Depression Scale (Short Form)^{127–130}

Administration

Ask the patient 15 questions for how he/she felt over the past week. Instruct the patient to respond either YES or NO. You may also ask the patient to complete the form using the self-rated form.

Scoring

Answers indicating depression are in bold; score 1 point for each one selected. Maximum score = 15; 0–4 = normal, depending on age, education, complaints; 5–8 = mild; 9–11 = moderate; 12–15 = severe

Choose the best answer for how you have felt over the past week:

1. Are you basically satisfied with your life? YES / **NO**
2. Have you dropped many of your activities and interests? **YES** / NO
3. Do you feel that your life is empty? **YES** / NO
4. Do you often get bored? **YES** / NO
5. Are you in good spirits most of the time? YES / **NO**
6. Are you afraid that something bad is going to happen to you? **YES** / NO
7. Do you feel happy most of the time? YES / **NO**
8. Do you often feel helpless? **YES** / NO
9. Do you prefer to stay at home, rather than going out and doing new things? **YES** / NO

10. Do you feel you have more problems with memory than most? **YES** / NO
 11. Do you think it is wonderful to be alive now? YES / **NO**
 12. Do you feel pretty worthless the way you are now? **YES** / NO
 13. Do you feel full of energy? YES / **NO**
 14. Do you feel that your situation is hopeless? **YES** / NO
 15. Do you think that most people are better off than you are? **YES** / NO
-

Table 9-6. Screening for Depression: The Patient Health Questionnaire (PHQ-9)^{11,37}

Administration

The PHQ-9 should be completed by the patient and scored by a staff person or clinician.

Scoring

Count the number (#) of boxes checked in a column. Multiply that number by the value indicated below, then add the subtotal to produce a total score. The possible range is 0–27. Use the table below to interpret the PHQ-9 score.

- Not at all (#) _____ × 0 = _____
- Several days (#) _____ × 1 = _____
- More than half the days (#) _____ × 2 = _____
- Nearly every day (#) _____ × 3 = _____

Total score: _____

Total Score	Depression Severity	Proposed Treatment Action
0–4	None–Minimal	None
5–9	Mild	Watchful waiting; repeat PHQ-9 at follow-up
10–14	Moderate	Treatment plan, consider counseling, follow up and/or pharmacotherapy
15–19	Moderately severe	Active treatment with pharmacotherapy and/or psychotherapy
20–27	Severe	Immediate initiation of pharmacotherapy and, if severe impairment or poor response to therapy, expedited referral to a mental health specialist for psychotherapy and/or collaborative management

Total Score	Depression Severity	Proposed Treatment Action
0–4	None–Minimal	None
5–9	Mild	Watchful waiting; repeat PHQ-9 at follow-up
10–14	Moderate	Treatment plan, consider counseling, follow up and/or pharmacotherapy
15–19	Moderately severe	Active treatment with pharmacotherapy and/or psychotherapy
20–27	Severe	Immediate initiation of pharmacotherapy and, if severe impairment or poor response to therapy, expedited referral to a mental health specialist for psychotherapy and/or collaborative management

Name: _____ Date: _____

Over the *last 2 weeks*, how often have you been bothered by any of the following problems?
(Please circle your answer.)

	Not at All	Several Days	More than Half the Days	Nearly Every Day
1. Little interest or pleasure in doing things	0	1	2	3
2. Feeling down, depressed, or hopeless	0	1	2	3
3. Trouble falling or staying asleep, or sleeping too much	0	1	2	3
4. Feeling tired or having little energy	0	1	2	3
5. Poor appetite or overeating	0	1	2	3
6. Feeling bad about yourself—or that you are a failure or have let yourself or your family down	0	1	2	3
7. Trouble concentrating on things, such as reading the newspaper or watching television	0	1	2	3
8. Moving or speaking so slowly that other people could have noticed. Or the opposite—being so fidgety or restless that you have been moving around a lot more than usual	0	1	2	3
9. Thoughts that you would be better off dead or of hurting yourself in some way	0	1	2	3

Add Columns, + +

Total Score*,

*Score is for healthcare provider incorporation

10. If you circled *any* problems, how *difficult* have these problems made it for you to do your work, take care of things at home, or get along with other people?
(Please circle your answer.)

Not Difficult at All Somewhat Difficult Very Difficult Extremely Difficult

A score of: 0–4 is considered non-depressed; 5–9 mild depression; 10–14 moderate depression; 15–19 moderately severe depression; and 20–27 severe depression.

PHQ-9 is adapted from PRIME ME TODAY™.
PHQ Copyright © 1999Pfour Inc. All rights reserved. Reproduced with permission. PRIME ME TODAY is a trademark of Pfour Inc.

Note: Perform suicide risk assessment in patients who respond positively to item 9 “Thoughts that you would be better off dead or of hurting yourself in some way.”

Additional information on administering the PHQ-2 and PHQ-9 can be found at: www.phqscreeners.com. (Copyright © 1999 Pfizer Inc. All rights reserved. Reproduced with permission. PRIME-MD® is a trademark of Pfizer Inc.)

Table 9-7. Screening for Dementia: The Mini-Cog⁴⁸

Administration

The test is administered as follows:

1. Instruct the patient to listen carefully to and remember three unrelated words and then to repeat the words.
2. Instruct the patient to draw the face of a clock, either on a blank sheet of paper or on a sheet with the clock circle already drawn on the page. After the patient puts the numbers on the clock face, ask him or her to draw the hands of the clock to read a specific time.
3. Ask the patient to repeat the three previously stated words.

Scoring

Give 1 point for each recalled word after the clock drawing test (CDT) distractor.

Patients recalling none of the three words are classified as demented (Score = 0).

Patients recalling all three words are classified as nondemented (Score = 3).

Patients with intermediate word recall of one to two words are classified based on the CDT (Abnormal = demented; Normal = nondemented).

Note: The CDT is considered normal if all numbers are present in the correct sequence and position, and the hands readably display the requested time.

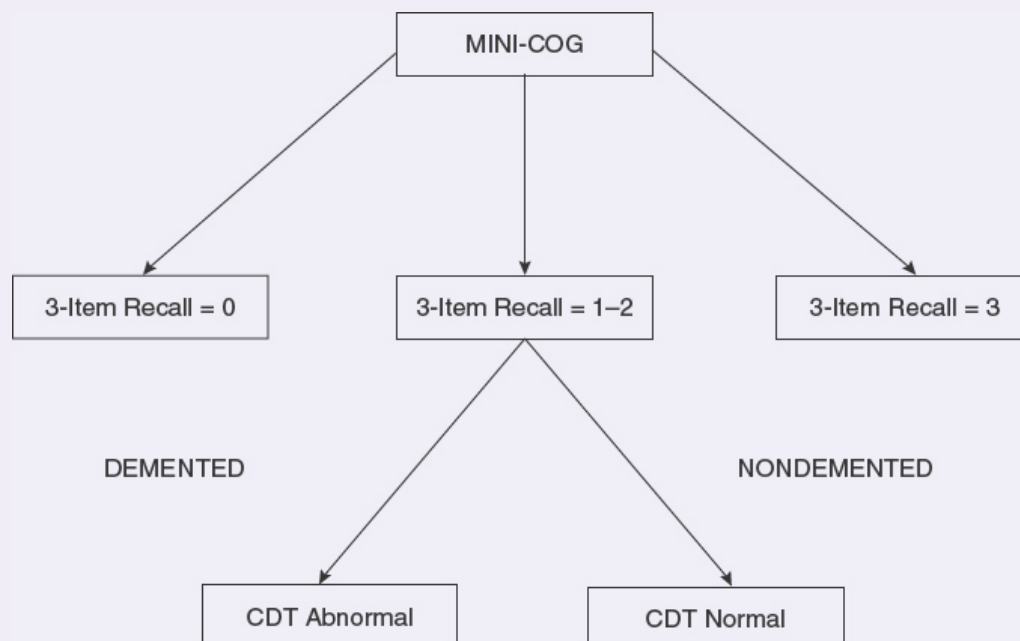

Table 9-8. Screening for Dementia: The Montreal Cognitive Assessment (MoCA)¹³¹

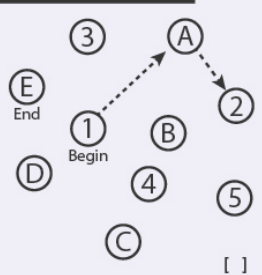
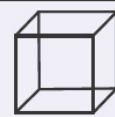

Administration

The Montreal Cognitive Assessment (MoCA) was designed as a rapid screening instrument for mild cognitive dysfunction. It assesses different cognitive domains: attention and concentration, executive functions, memory, language, visuoconstructional skills, conceptual thinking, calculations, and orientation. Time to administer the MoCA is approximately 10 minutes.

Scoring

Sum all subscores listed on the right-hand side. Add one point for an individual who has 12 years or fewer of formal education, for a possible maximum of 30 points. A final total score of 26 and above is considered normal.

NAME:
Education: Date of birth:
Sex: DATE:

VISUOSPATIAL / EXECUTIVE		Copy cube		Draw Clock (Ten past eight) (3 points)		SCORE
				<div style="border: 1px solid black; width: 100px; height: 100px; margin: 0 auto;"></div>		<div style="display: flex; justify-content: space-between; font-size: small;"> [] Contour [] Numbers [] Hands </div> <div style="text-align: right; font-size: large;">___/5</div>
NAMING						
						<div style="display: flex; justify-content: space-between; font-size: small;"> [] [] [] </div> <div style="text-align: right; font-size: large;">___/3</div>
MEMORY		<div style="display: flex; justify-content: space-around; font-size: small;"> ROSE CHAIR SPOON HOUSE RED </div>				<div style="font-size: small;">No points</div>
Read list of words, subject must repeat them. Do 2 trials, even if 1st trial is successful. Do a recall after 5 minutes.		<div style="display: flex; justify-content: space-between; font-size: small;"> 1st trial 2nd trial </div>				<div style="font-size: small;">No points</div>
ATTENTION		Read list of digits (1 digit /sec.). Subject has to repeat them in the forward order [] 3 2 7 4 5 Subject has to repeat them in the backward order [] 2 7 4				<div style="font-size: large;">___/2</div>
Read list of letters. The subject must point with his finger at each letter C. No points if ≥ 2 errors.		[] F B C A M N C C J K L B C F C K D E C C J A M O F A				<div style="font-size: large;">___/1</div>
Serial 7 subtraction starting at 100 [] 95 [] 86 [] 76 [] 65 [] 45		4 or 5 correct subtractions: 3 pts, 2 or 3 correct: 2pts, 1 correct: 1pt, 0 correct: 0pt				<div style="font-size: large;">___/3</div>
LANGUAGE		Repeat: I only know that Judy is the one to help today. [] The cat always hid under the couch when dogs were in the room. []				<div style="font-size: large;">___/2</div>
Fluency / Name maximum number of words in one minute that begin with the letter F [] ____ (N ≥ 11 words)						<div style="font-size: large;">___/1</div>
ABSTRACTION		Similarity between e.g. banana - orange = fruit [] train - bicycle [] watch - ruler				<div style="font-size: large;">___/2</div>
DELAYED RECALL		<div style="display: flex; justify-content: space-around; font-size: small;"> Has to recall words ROSE CHAIR SPOON HOUSE RED </div>				<div style="font-size: large;">___/5</div>
WITH NO CUE		<div style="display: flex; justify-content: space-around; font-size: small;"> [] [] [] [] [] </div>				<div style="font-size: small;">Points for UNCUED recall only</div>
Optional		<div style="display: flex; justify-content: space-around; font-size: small;"> Category cue Multiple choice cue </div>				<div style="font-size: small;">Points for UNCUED recall only</div>
ORIENTATION		[] Date [] Month [] Year [] Day [] Place [] City				<div style="font-size: large;">___/6</div>
Administered by: _____		Normal ≥ 26 / 30 TOTAL ___/30 Add 1 point if ≤ 12 yrs edu				

Copies are available at www.mocatest.org.

REFERENCES

- Purves D, Augustine GJ, Fitzpatrick D, et al. *Neuroscience*. 4th ed. Sinauer Associates, Inc.; 2008.
- Stahl SM. *Stahl's Essential Psychopharmacology: Neuroscientific Basis and Practical Applications*. 4th ed. Cambridge University Press; 2013.
- American Psychiatric Association. *Diagnostic and Statistical Manual of Mental Disorders*. 5th ed. Washington, DC: American Psychiatric Press; 2013.
- Substance Abuse and Mental Health Services Administration. *Key Substance Use and Mental Health Indicators in the United States: Results From the 2017 National Survey on Drug Use and Health (HHS Publication No. SMA 18-5068, NSDUH Series H-53)*. Rockville, MD: Center

for Behavioral Health Statistics and Quality, Substance Abuse and Mental Health Services Administration; 2018. Available from <https://www.samhsa.gov/data/>. Accessed November 11, 2018.

5. Olfson M, Kroenke K, Wang S, et al. Trends in office-based mental health care provided by psychiatrists and primary care physicians. *J Clin Psychiatry*. 2014;75(3):247–253.
6. Cannarella Lorenzetti R, Jacques CH, Donovan C, et al. Managing difficult encounters: understanding physician, patient, and situational factors. *Am Fam Physician*. 2013;87(6):419–425.
7. Oexle N, Corrigan PW. Understanding mental illness stigma towards persons with multiple stigmatized conditions: implications of intersectionality theory. *Psychiatr Serv*. 2018;69(5):587–589.
8. Staab JP, Datto CJ, Weinreig RM, et al. Detection and diagnosis of psychiatric disorders in primary medical care settings. *Med Clin North Am*. 2001;85(3):579–596.
9. Ansseau M, Dierick M, Buntinkx F, et al. High prevalence of mental disorders in primary care. *J Affect Disord*. 2004;78(1):49–55.
10. Kroenke K, Spitzer RL, deGruy FV, et al. A symptom checklist for screen for somatoform disorders in primary care. *Psychosomatics*. 1998;39(3):263–272.
11. Spitzer RL, Kroenke K, Williams JB, et al. Validation and utility of a self-report version of PRIME-MD: the PHQ Primary Care Study. Primary care evaluation of mental disorders. Patient health questionnaire. *JAMA*. 1999;282(18):1737–1744.
12. Kroenke K, Sharpe M, Sykes R. Revising the classification of somatoform disorders: key questions and preliminary recommendations. *Psychosomatics*. 2007;48(4):277–285.
13. Kroenke K, Spitzer RL, Williams JB, et al. An ultra-brief screening scale for anxiety and depression: the PHQ-4. *Psychosomatics*. 2009;50(6):613–621.
14. Spitzer RL, Kroenke K, Williams JB, et al. A brief measure for assessing generalized anxiety disorder: the GAD 7. *Arch Int Med*. 2006;166(10):1092–1097.
15. Kroenke K, Spitzer RL, Williams JB, et al. Anxiety disorders in primary care: prevalence, impairment, comorbidity, and detection. *Ann Int Med*. 2007;146(5):317–325.
16. Lowe B, Grafe K, Zipfel S, et al. Detecting panic disorder in medical and psychosomatic outpatients—comparative validation of the Hospital Anxiety and Depression Scale, the Patient Health Questionnaire, a screening question, and physicians diagnosis. *J Psychosom Res*. 2003;55(6):515–519.
17. Kessler RC, Chiu WT, Demler O, et al. Prevalence, severity, and comorbidity of 12-month DSM-IV disorders in the National Comorbidity Survey Replication. *Arch Gen Psychiatry*. 2005;62(6):617–627.
18. Conradt M, Cavanagh M, Franklin J, et al. Dimensionality of the Whiteley Index: assessment of hypochondriasis in an Australian sample of primary care patients. *J Psychosom Res*. 2006;60(2):137–143.
19. Pilowsky U. Dimensions of hypochondriasis. *Br J Psychiatry*. 1967;113(494):89–93.
20. Compton WM, Thomas YF, Stinson FS, et al. Prevalence, correlates, disability, and comorbidity of DSM-IV drug abuse and dependence in the United States—results from the national epidemiologic survey on alcohol and related conditions. *Arch Gen Psychiatry*. 2007;64(5):566–576.
21. Hepner KA, Rowe M, Rost K, et al. The effect of adherence to practice guidelines on depression outcomes. *Ann Int Med*. 2007;147(5):320–329.

22. Gunderson JG. Clinical practice. Borderline personality disorder. *N Engl J Med*. 2011;364(21):2037–2042.
23. National Institutes of Mental Health. Any Mental Illness (AMI) Among Adults. 2017. Available at <http://www.nimh.nih.gov/health/statistics/prevalence/any-mental-illness-ami-among-adults.shtml>. Accessed November 11, 2018.
24. Connor K, Kobak K, Churchill L, et al. Mini-SPIN: a brief screening assessment for generalized social anxiety disorder. *Depress Anxiety*. 2001;14(2):137–140.
25. Mancini C, Van Ameringen M, Pipe B, et al. Development and validation of self-report psychiatric screening tool: MACSCREEN [poster]. Anxiety Disorders Association of America 23rd Annual Conference; March 27–30; Toronto, Canada. 2003.
26. U.S. Preventive Services Task Force. Screening for depression in adults: recommendations and rationale. 2016. Available at <https://www.uspreventiveservicestaskforce.org/Page/Document/UpdateSummaryFinal/depression-in-adults-screening1>. Accessed November 11, 2018.
27. Whooley MA, Avins AL, Miranda J, et al. Case-finding instruments for depression. Two questions are as good as many. *J Gen Intern Med*. 1997;12(7):439–445.
28. Kroenke K. Patients presenting with somatic complaints: epidemiology, psychiatric comorbidity, and management. *Int J Methods Psychiatr Res*. 2003;12(1):34–43.
29. Kroenke K. The interface between physical and psychological symptoms. Primary Care Companion. *J Clin Psychiatry*. 2003;5(Suppl 7):11.
30. Dwamena FC, Lyles JS, Frankel RM, et al. In their own words: qualitative study of high-utilising primary care patients with medically unexplained symptoms. *BMC Fam Pract*. 2009;10:67.
31. Aaron LA, Buchwald D. A review of the evidence for overlap among unexplained clinical conditions. *Ann Intern Med*. 2001;134(9 Pt 2):868–881.
32. Mathias CW, Michael Furr R, Sheftall AH, et al. What's the harm in asking about suicidal ideation? *Suicide Life Threat Behav*. 2012;42(3):341–351.
33. Strub RL, Black FW. *The Mental Status Examination in Neurology*. 2nd ed. Philadelphia, PA: FA Davis; 1985.
34. National Institutes of Mental Health. Major Depression. Available at <https://www.nimh.nih.gov/health/statistics/major-depression.shtml>. Accessed November 26, 2018.
35. Gaillard, A, Le Strat Y, Mandelbrot L, et al. Predictors of postpartum depression: prospective study of 264 women followed during pregnancy and postpartum. *Psychiatry Res*. 2014;215(2):341–346.
36. Siu AL; US Preventive Services Task Force (USPSTF), Bibbins-Domingo K, et al. Screening for depression in adults: US Preventive Services Task Force Recommendation Statement. *JAMA*. 2016;315(4):380–387.
37. Kroenke K, Spitzer RL, Williams JB. The patient health questionnaire-2: validity of a two-item depression screener. *Med Care*. 2003;41(11):1284–1292.
38. American Association of Suicidology. *Suicide in the USA—2016 Data*. Washington, DC; 2014. Available at https://www.suicidology.org/Portals/14/docs/Resources/FactSheets/2016/2016http://suicideprevention.nv.gov/uploadedFiles/suicidepreventionnv.gov/content/SP/CRSF/Mtgs/2018/2016_AAS_USA_data.pdf. Accessed November 11, 2018.

39. Centers for Disease Control and Prevention. *Suicide: Facts at a Glance*. Atlanta, GA; 2015. Available at <http://www.cdc.gov/ViolencePrevention/pdf/Suicide-DataSheet-a.pdf>. Accessed November 28, 2018.
40. Kann L, McManus T, Harris WA, et al. Youth risk behavior surveillance—United States, 2017. *MMWR Surveill Summ*. 2018;67(8):1–114.
41. U.S. Preventive Services Task Force. Final recommendation statement. Suicide risk in adolescents, adults, and older adults: screening. Available at <https://www.uspreventiveservicestaskforce.org/Page/Document/RecommendationStatementFinal/suicide-risk-in-adolescents-adults-and-older-adults-screening>. Accessed November 26, 2018.
42. Moyer VA; U.S. Preventive Services Task Force. Screening for cognitive impairment in older adults: U.S. Preventive Services Task Force recommendation statement. *Ann Intern Med*. 2014;160(11):791–797.
43. Alzheimer’s Association. 2018 Alzheimer’s disease: facts and figures. Available at <http://www.alz.org/facts/#prevalence>. Accessed November 26, 2018.
44. Mayeux R. Clinical practice. Early Alzheimer’s disease. *N Engl J Med*. 2010;362(23):2194–2201.
45. Daviglus ML, Bell CC, Berrettini W, et al. National Institutes of Health State-of-the-Science Conference statement: preventing Alzheimer disease and cognitive decline. *Ann Intern Med*. 2010;153(3):176–181.
46. Rabins PV, Blass DM. In the clinic. Dementia. *Ann Intern Med*. 2014;161(3):ITC1.
47. Marcantonio ER. In the clinic. Delirium. *Ann Intern Med*. 2011;154(11):ITC6-1.
48. Borson S, Scanlan JM, Chen P, et al. The Mini-Cog as a screen for dementia: validation in a population-based sample. *J Am Geriatr Soc*. 2003;51(10):1451–1454.
49. Tsoi KK, Chan JY, Hirai HW, et al. Cognitive tests to detect dementia: a systematic review and meta-analysis. *JAMA Intern Med*. 2015;175(9):1450–1458.
50. Langa KM, Levine DA. The diagnosis and management of mild cognitive impairment: a clinical review. *JAMA*. 2014;312(23):2551–2561.
51. Montreal Cognitive Assessment. 2015. Available at <http://www.mocatest.org/>. Accessed November 26, 2018.
52. Liew TM, Feng L, Gao Q, et al. Diagnostic utility of Montreal Cognitive Assessment in the Fifth Edition of Diagnostic and Statistical Manual of Mental Disorders: major and mild neurocognitive disorders. *J Am Med Dir Assoc*. 2015;16(2):144–148.
53. Roalf DR, Moberg PJ, Xie SX, et al. Comparative accuracies of two common screening instruments for classification of Alzheimer’s disease, mild cognitive impairment, and healthy aging. *Alzheimers Dement*. 2013;9(5):529–537.
54. Lin JS, O’Connor E, Rossom RC, et al. Screening for cognitive impairment in older adults: an evidence update for the U.S. Preventive Services Task Force. 2013. Evidence Syntheses No. 107. Available at <http://www.ncbi.nlm.nih.gov/books/NBK174643/>. Accessed November 12, 2018.
55. Albert MS, DeKosky ST, Dickson D, et al. The diagnosis of mild cognitive impairment due to Alzheimer’s disease: recommendations from the National Institute on Aging-Alzheimer’s Association workgroups on diagnostic guidelines for Alzheimer’s disease. *Alzheimers Dement*. 2011;7(3):270–279.

56. Markwick A, Zamboni G, Jager CA. Profiles of cognitive subtest impairment in the Montreal Cognitive Assessment (MoCA) in a research cohort with normal Mini-Mental State Examination (MMSE) scores. *J Clin Exp Neuropsychol*. 2012;34(7):750–757.
57. Peters ME, Rosenberg PB, Steinberg M, et al. Neuropsychiatric symptoms as risk factors for progression from CIND to dementia: The Cache County Study. *Am J Geriatr Psychiatry*. 2013;21(11):1116–1124.
58. McKhann GM, Knopman DS, Chertkow H, et al. The diagnosis of dementia due to Alzheimer's disease: recommendations from the National Institute on Aging–Alzheimer's Association workgroups on diagnostic guidelines for Alzheimer's disease. *Alzheimers Dement*. 2011;7(3):263–269.
59. Wong CL, Holroyd-Leduc J, Simel DL, et al. Does this patient have delirium?: value of bedside instruments. *JAMA*. 2010;304(7):779–786.
60. O'Mahony R, Murthy L, Akunne A, et al.; Guideline Development Group. Synopsis of the National Institute for Health and Clinical Excellence guideline for prevention of delirium. *Ann Intern Med*. 2011;154(11):746–751.
61. Seth P, Scholl L, Rudd RA, et al. Overdose deaths involving opioids, cocaine, and psychostimulants—United States, 2015–2016. *MMWR Morb Mortal Wkly Rep*. 2018;67(12):349–358.
62. US Preventive Services Task Force, Curry SJ, Krist AH, et al. Screening and behavioral counseling to reduce unhealthy alcohol use in adolescents and adults: US Preventive Services Task Force Recommendation Statement. *JAMA*. 2018;320(18):1899–1909.
63. Moyer VA; U.S. Preventive Services Task Force. Primary care behavioral interventions to reduce illicit drug and nonmedical pharmaceutical use in children and adolescents: U.S. Preventive Services Task Force recommendation statement. *Ann Intern Med*. 2014;160(9):634–639.
64. Yang Y, Cui Y, Sang K, et al. Ketamine blocks bursting in the lateral habenula to rapidly relieve depression. *Nature*. 2018;554(7692):317–322.
65. Hugdahl K, Løberg EM, Nygård M. Left temporal lobe structural and functional abnormality underlying auditory hallucinations in schizophrenia. *Front Neurosci*. 2009;3(1):34–45.
66. Olabi B, Ellison-Wright I, McIntosh AM, et al. Are there progressive brain changes in schizophrenia? A meta-analysis of structural magnetic resonance imaging studies. *Biol Psychiatry*. 2011;70(1):88–96.
67. Lenet AE. Shifting focus: from group patterns to individual neurobiological differences in attention-deficit/hyperactivity disorder. *Biol Psychiatry*. 2017;82(9):e67–e69.
68. Li B, Mody M. Cortico-striato-thalamo-cortical circuitry, working memory, and obsessive–compulsive disorder. *Front Psychiatry*. 2016;7:78.
69. Ikuta T, DeRosse P, Argyelan M, et al. Subcortical modulation in auditory processing and auditory hallucinations. *Behav Brain Res*. 2015;295:78–81.
70. Eichenbaum H. The hippocampus and declarative memory: cognitive mechanisms and neural codes. *Behav Brain Res*. 2001;127(1–2):199–207.
71. Ofen N, Kao YC, Sokol-Hessner P, et al. Development of the declarative memory system in the human brain. *Nat Neurosci*. 2007;10(9):1198–1205.
72. Bannerman DM, Rawlins JN, McHugh SB, et al. Regional dissociations within the hippocampus—memory and anxiety. *Neurosci Biobehav Rev*. 2004;28(3):273–283.

73. Hampel H, Bürger K, Teipel SJ, et al. Core candidate neurochemical and imaging biomarkers of Alzheimer's disease. *Alzheimers Dement*. 2008;4(1):38–48.
74. Campbell S, MacQueen G. The role of the hippocampus in the pathophysiology of major depression. *J Psychiatry Neurosci*. 2004;29(6):417–426.
75. Joëls M. Functional actions of corticosteroids in the hippocampus. *Eur J Pharmacol*. 2008;583(2–3):312–321.
76. Karl A, Schaefer M, Malta LS, et al. A meta-analysis of structural brain abnormalities in PTSD. *Neurosci Biobehav Rev*. 2006;30(7):1004–1031.
77. Kempton MJ, Salvador Z, Munafò MR, et al. Structural neuroimaging studies in major depressive disorder. Meta-analysis and comparison with bipolar disorder. *Arch Gen Psychiatry*. 2011;68(7):675–690.
78. Bremner JD. Traumatic stress: effects on the brain. *Dialogues Clin Neurosci*. 2006;8(4):445–461.
79. Chen CH, Suckling J, Lennox BR, et al. A quantitative meta-analysis of fMRI studies in bipolar disorder. *Bipolar Disord*. 2011;13(1):1–15.
80. Gusnard DA, Akbudak E, Shulman GL, et al. Medial prefrontal cortex and self-referential mental activity: relation to a default mode of brain function. *Proc Natl Acad Sci U S A*. 2001;98(7):4259–4264.
81. Meyer-Lindenberg AS, Olsen RK, Kohn PD, et al. Regionally specific disturbance of dorsolateral prefrontal-hippocampal functional connectivity in schizophrenia. *Arch Gen Psychiatry*. 2005;62(4):379–386.
82. Pia L, Tamietto M. Unawareness in schizophrenia: neuropsychological and neuroanatomical findings. *Psychiatry Clin Neurosci*. 2006;60(5):531–537.
83. Potkin SG, Turner JA, Brown GG, et al. Working memory and DLPFC inefficiency in schizophrenia: The FBIRN study. *Schizophr Bull*. 2009;35(1):19–31.
84. Bush G. Attention-deficit/hyperactivity disorder and attention networks. *Neuropsychopharmacology*. 2010;35(1):278–300.
85. Keener MT, Phillips ML. Neuroimaging in bipolar disorder: a critical review of current findings. *Curr Psychiatry Rep*. 2007;9(6):512–520.
86. Koenigs M, Grafman J. The functional neuroanatomy of depression: distinct roles for ventromedial and dorsolateral prefrontal cortex. *Behav Brain Res*. 2009;201(2):239–243.
87. Schmidt CK, Khalid S, Loukas M, et al. Neuroanatomy of anxiety: a brief review. *Cureus*. 2018;10(1):2055.
88. Maia TV, Cooney RE, Peterson BS. The neural bases of obsessive compulsive disorder in children and adults. *Dev Psychopathol*. 2008;20(4):1251–1283.
89. Aupperle RL, Allard CB, Grimes EM, et al. Dorsolateral prefrontal cortex activation during emotional anticipation and neuropsychological performance in posttraumatic stress disorder. *Arch Gen Psychiatry*. 2012;69(4):360–371.
90. Kaufman LD, Pratt J, Levine B, et al. Executive deficits detected in mild Alzheimer's disease using the antisaccade task. *Brain Behav*. 2012;2(1):15–21.
91. Kringelbach ML. The human orbitofrontal cortex: linking reward to hedonic experience. *Nat Rev Neurosci*. 2005;6(9):691–702.

92. Etkin A, Wager TD. Functional neuroimaging of anxiety: a meta-analysis of emotional processing in PTSD, social anxiety disorder and specific phobia. *Am J Psychiatry*. 2007;164(10):1476–1488.
93. Leech R, Sharp DJ. The role of the posterior cingulate cortex in cognition and disease. *Brain*. 2014;137(1):12–32.
94. Mayberg HS, Liotti M, Brannan SK, et al. Reciprocal limbic-cortical function and negative mood: converging PET findings in depression and normal sadness. *Am J Psychiatry*. 1999;156(5):675–682.
95. Hamani C, Mayberg H, Stone S, et al. The subcallosal cingulate gyrus in the context of major depression. *Biol Psychiatry*. 2011;69(4):301–308.
96. Maddock RJ, Garrett AS, Buonocore MH. Remembering familiar people: the posterior cingulate cortex and autobiographical memory retrieval. *Neuroscience*. 2001;104(3):667–676.
97. Maddock RJ, Garrett AS, Buonocore MH. Posterior cingulate cortex activation by emotional words: fMRI evidence from a valence detection task. *Hum Brain Mapp*. 2003;18(1):30–41.
98. Bush G, Frazier JA, Rauch SL, et al. Anterior cingulate cortex dysfunction in attention-deficit/hyperactivity disorder revealed by fMRI and counting stroop. *Biol Psychiatry*. 1999;45(12):1542–1552.
99. McGovern RA, Sheth SA. Role of the dorsal anterior cingulate cortex in obsessive-compulsive disorder: converging evidence from cognitive neuroscience and psychiatric neurosurgery. *J Neurosurg*. 2017;126(1):132–147.
100. Milad MR, Furtak SC, Greenberg JL, et al. Deficits in conditioned fear extinction in obsessive-compulsive disorder and neurobiological changes in the fear circuit. *JAMA Psychiatry*. 2013;70(6):608–618; quiz 554.
101. McClure EB, Monk CS, Nelson EE, et al. Abnormal attention modulation of fear circuit function in pediatric generalized anxiety disorder. *Arch Gen Psychiatry*. 2007;64(1):97–106.
102. Fornito A, Yücel M, Dean B, et al. Anatomical abnormalities of the anterior cingulate cortex in schizophrenia: bridging the gap between neuroimaging and neuropathology. *Schizophr Bull*. 2009;35(5):973–993.
103. Mundy P. The neural basis of social impairments in autism: the role of the dorsal medial-frontal cortex and anterior cingulate system. *J Child Psychol Psychiatry*. 2003;44(6):793–809.
104. Goard M, Dan Y. Basal forebrain activation enhances cortical coding of natural scenes. *Nat Neurosci*. 2009;12(11):1444–1449.
105. Di Chiara G, Bassareo V, Fenu S, et al. Dopamine and drug addiction: the nucleus accumbens shell connection. *Neuropharmacology*. 2004;47 Suppl 1:227–241.
106. Aylward EH, Reiss AL, Reader MJ, et al. Basal ganglia volumes in children with attention-deficit hyperactivity disorder. *J Child Neurol*. 1996;11(2):112–115.
107. Perez-Costas E, Melendez-Ferro M, Roberts RC. Basal ganglia pathology in schizophrenia: dopamine connection and anomalies. *J Neurochem*. 2010;113(2):287–302.
108. Welter ML, Burbaud P, Fernandez-Vidal S, et al. Basal ganglia dysfunction in OCD: subthalamic neuronal activity correlates with symptoms severity and predicts high-frequency stimulation efficacy. *Transl Psychiatry*. 2011;1(5):e5.
109. Maletic V, Raison C. Integrated neurobiology of bipolar disorder. *Front Psychiatry*. 2014;5:98.
110. Andres KH, Düring MV, Veh RW. Subnuclear organization of the rat habenular complexes. *J Comp Neurol*. 1999;407(1):130–150.

111. Matsumoto M, Hikosaka O. Lateral habenula as a source of negative reward signals in dopamine neurons. *Nature*. 2007;447(7148):1111–1115.
112. Hikosaka O. The habenula: from stress evasion to value-based decision-making. *Nat Rev Neurosci*. 2010;11(7):503–513.
113. Luo J. Effects of ethanol on the cerebellum: advances and prospects. *Cerebellum*. 2015;14(4):383–385.
114. Ropper AH, Samuels MA, Klein JP. *Adams and Victor's Principles of Neurology*. 10th ed. McGraw-Hill Education; 2014.
115. Phan KL, Wager T, Taylor SF, et al. Functional neuroanatomy of emotion: a meta-analysis of emotion activation studies in PET and fMRI. *NeuroImage*. 2002;16(2):331–348.
116. Tamminga CK, Thaker GK, Buchanan R, et al. Limbic system abnormalities identified in schizophrenia using positron emission tomography using fluorodeoxyglucose and neocortical alterations with deficit syndrome. *Arch Gen Psych*. 1992;49(7):522–530.
117. Pandya M, Altinay M, Malone Jr DA, et al. Where in the brain is depression? *Curr Psychiatry Rep*. 2012;14(6):634–642.
118. Blond BN, Fredericks CA, Blumberg HP. Functional neuroanatomy of bipolar disorder: structure, function, and connectivity in an amygdala-anterior paralimbic neural system. *Bipolar Disord*. 2012;14(4):340–355.
119. Martin EI, Ressler KJ, Binder E, et al. The neurobiology of anxiety disorder: brain imaging, genetics, and psychoneuroendocrinology. *Psychiatr Clin North Am*. 2009;32(3):549–575.
120. Sherin JE, Nemeroff CB. Post-traumatic stress disorder: the neurobiological impact of psychological trauma. *Dialogues Clin Neurosci*. 2011;13(3):263–278.
121. Menon V. Salience Network. In: Toga AW, ed. *Brain Mapping: An Encyclopedic Reference*. Academic Press: Elsevier; 2015:597–611.
122. Taylor KS, Seminowicz DA, Davis KD. Two systems of resting state connectivity between the insula and cingulate cortex. *Hum Brain Mapp*. 2009;30(9):2731–2745.
123. Whitfield-Gabrieli S, Ford JM. Default mode network activity and connectivity in psychopathology. *Annu Rev Clin Psychol*. 2012;8:49–76.
124. Yehuda R, Hoge CW, McFarlane AC, et al. Post-traumatic stress disorder. *Nat Rev Dis Primers*. 2015;1:15057.
125. Manoliu A, Meng C, Brandl F, et al. Insular dysfunction within the salience network is associated with severity of symptoms and aberrant inter-network connectivity in major depressive disorder. *Front Hum Neurosci*. 2014;7:930.
126. Manoliu A, et al. Aberrant dependence of default mode/central executive network interactions on anterior insular salience network activity in schizophrenia. *Schizophr Bull*. 2014;40(2):428–437.
127. Yesavage JA, Brink TL, Lum O, et al. Screening tests for geriatric depression. *Clinical Gerontologist*. 1982;1:37–44.
128. Yesavage JA, Brink TL, Rose TL, et al. Development and validation of a geriatric depression screening scale: a preliminary report. *J Psychiatr Res*. 1983;17(1):37–49.
129. Sheikh JI, Yesavage JA. Geriatric Depression Scale (GDS): Recent evidence and development of a shorter version. *Clinical Gerontology: A Guide to Assessment and Intervention*. New York: The Haworth Press; 1986:165–173.

130. Sheikh JJ, Yesavage JA, Brooks JO 3rd, et al. Proposed factor structure of the Geriatric Depression Scale. *Int Psychogeriatr*. 1991;3(1):23–28.
131. Nasreddine ZS, Phillips NA, Bédirian V, et al. The Montreal Cognitive Assessment, MoCA: a brief screening tool for mild cognitive impairment. *J Am Geriatr Soc*. 2005;53(4):695–699.

CHAPTER 10

Skin, Hair, and Nails

The Bates' suite offers these additional resources to enhance learning and facilitate understanding of this chapter:

- *Bates' Pocket Guide to Physical Examination and History Taking*, 9th edition
- *Bates' Visual Guide to Physical Examination* (Vol. 6: Skin)
- thePoint online resources, for students and instructors:
<http://thepoint.lww.com>

ANATOMY AND PHYSIOLOGY

The skin keeps the body in homeostasis despite daily assaults from the environment. It retains body fluids while protecting underlying tissues from microorganisms, harmful substances, and radiation. It modulates body temperature and synthesizes vitamin D. Hair, nails, and sebaceous and sweat glands are considered appendages of the skin. The skin and its appendages undergo many changes during aging.

See Chapter 27, Older Adult, pp. 1144–1145, to review skin changes with aging.

Skin

The skin is the heaviest single organ of the body, accounting for approximately 16% of body weight and covering an area of roughly 1.2 to 2.3/m². It contains three layers: the epidermis, the dermis, and the subcutaneous tissues (Fig. 10-1).

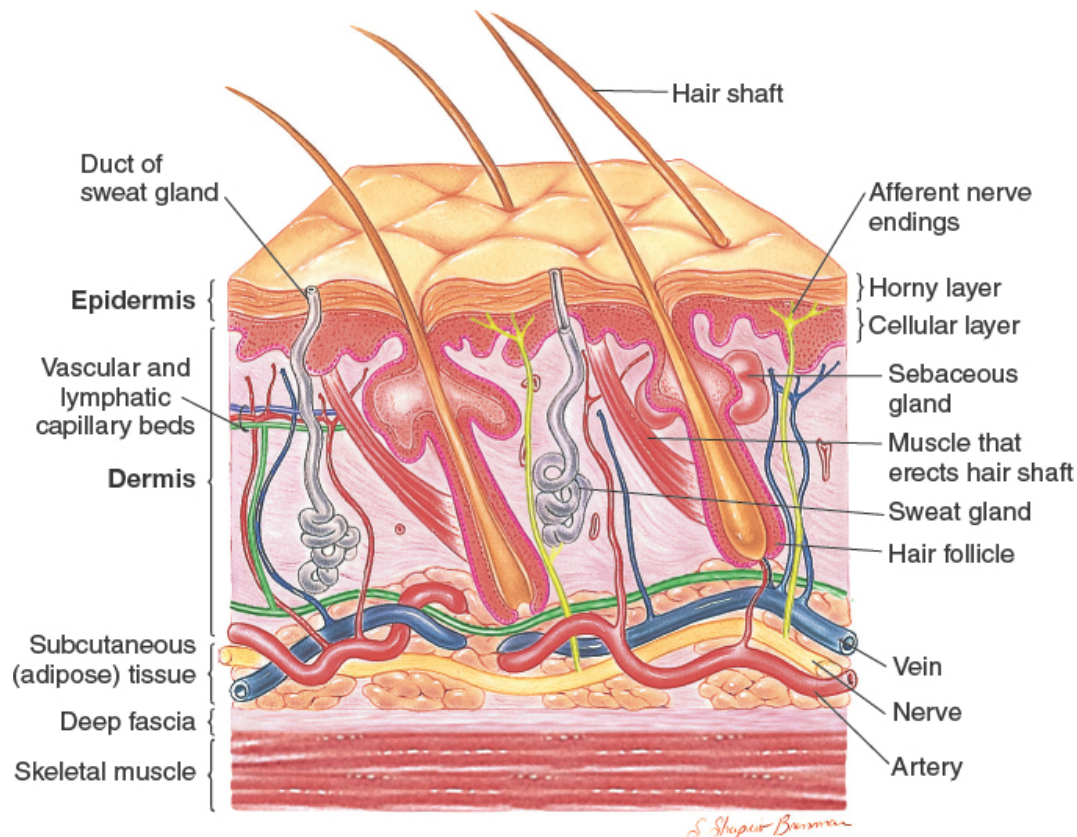

FIGURE 10-1. Structure of skin and subcutaneous tissue.

The most superficial layer, the **epidermis**, is a thin avascular keratinized epithelium consisting of two layers: an outer horny *stratum corneum* of dead keratinized cells and an inner cellular layer, the *stratum basale* and the *stratum spinosum*, also known as the malpighian layer, where both melanin and keratin are formed. Migration from the inner to the outer layer takes approximately 1 month.

The epidermis depends on the underlying vascularized dermis for nutrition. The **dermis** is a dense layer of interconnecting collagen and elastic fibers containing epidermal appendages such as *pilosebaceous glands* (oil glands), sweat glands, hair follicles, and most of the terminals of the cutaneous nerves. Inferiorly, the dermis merges with *subcutaneous* fatty tissue, or *adipose* tissue.

Normal skin color depends on the amount and type of melanin but is also influenced by underlying vascular structures, changing hemodynamics, and changes in carotene and bilirubin.

The amount of *melanin*, a brownish pigment, is genetically determined and increased by exposure to sunlight. Hemoglobin in the red blood cells transports oxygen in the form of *oxyhemoglobin*, a bright red pigment in the arteries and capillaries that causes reddening of the skin. After passing through the capillary bed and releasing oxygen to the tissues, the darker bluer pigment of *deoxyhemoglobin* circulates in the veins. The scattering of light through the turbid superficial layers of the skin or blood vessels also makes the veins look bluer and less red than circulating venous blood.

Pallor indicates anemia.

Cyanosis, a blue color, can indicate decreased oxygen in the blood or decreased blood flow in response to a cold environment.

Carotene, a yellow pigment, is found in the subcutaneous fat and heavily keratinized areas such as the palms and soles. *Bilirubin*, a yellow-brown pigment, arises from the breakdown of heme in the red blood cells.

Jaundice, or yellowing of the skin, results from increased bilirubin.

Hair

Adults have two types of hair: **vellus hair**, which is short, fine, inconspicuous, and relatively unpigmented, and **terminal hair**, which is coarser, thicker, more conspicuous, and usually pigmented. Scalp hair and eyebrows are examples of terminal hair.

Nails

Nails protect the distal ends of the fingers and toes. The firm rectangular and usually curving *nail plate* gets its pink color from the vascular *nail bed* to which the plate is firmly attached (Figs. 10-2 and 10-3). Note the whitish moon, or *lunula*, and the free edge of the nail plate. Roughly one-fourth of the nail plate, the *nail root*, is covered by the proximal nail fold. The **cuticle** extends from the fold and, functioning as a seal, protects the space between the fold and the plate from external moisture. *Lateral nail folds* cover the

sides of the nail plate. Note that the angle between the proximal nail fold and nail plate is normally less than 180 degrees.

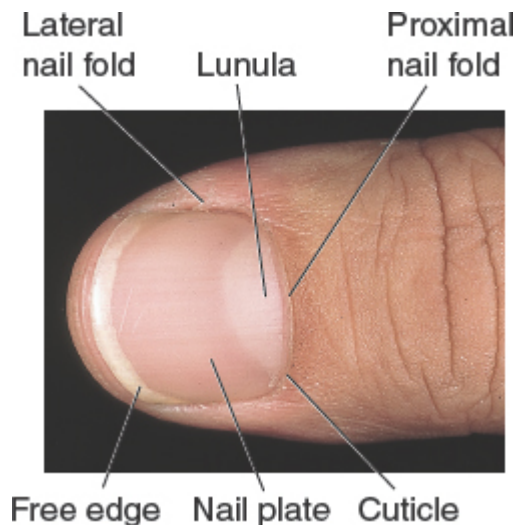

FIGURE 10-2. Surface structures of the fingernail.

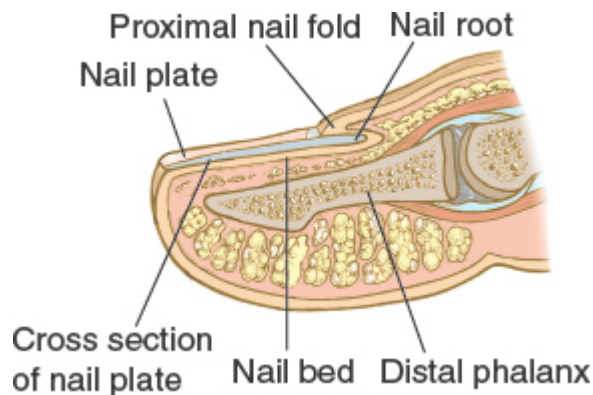

FIGURE 10-3. Cross-section of fingertip.

Fingernails grow approximately 0.1 mm daily; toenails grow more slowly.

Pilosebaceous Glands and Sweat Glands

Pilosebaceous glands (*oil glands*) produce a fatty substance secreted onto the skin surface through the hair follicles. These glands are present on all skin surfaces except the palms and soles.

Sweat glands are of two types: eccrine and apocrine. The **eccrine sweat glands** are widely distributed, open directly onto the skin surface, and help to

control body temperature by their sweat production. In contrast, the **apocrine sweat glands** are found chiefly in the axillary and genital regions and usually open into hair follicles. Bacterial decomposition of apocrine sweat is responsible for adult body odor.

HEALTH HISTORY: GENERAL APPROACH

As with any other system in the body, the diagnosis of skin diseases involves a thorough history and examination. Understanding symptoms that accompany skin lesions such as itching or pain may help in the clinical diagnosis. Since clinical diagnosis is paramount in dermatology, a carefully directed history will help you refine the diagnostic possibilities and may assist in identifying further investigations or address issues that may be important for optimal management.¹ Certain relevant aspects of skin disease processes such as duration, evolution, periodicity, and prior episodes of a similar type are often familiar to the patient; therefore, a careful interview to obtain this information is critical. Similarly, if lesions are not visible, then diagnosis may depend on the patient's description and recollection. It is also important to obtain the patient's medical history since a number of systemic diseases may have cutaneous features and manifestations. Any exposures related during a careful history (e.g., dietary items, cosmetics, work chemicals, sunlight, medications, foreign travel) may potentially be important causes of dermatologic diseases.

Common or Concerning Symptoms

- Lesions
- Rashes and itching (pruritus)
- Hair loss and nail changes

Lesions

A **lesion** is any single area of altered skin. It may be solitary or multiple. Look for lesions suggesting melanoma, basal cell carcinoma (BCC), or squamous cell carcinoma (SCC) throughout the skin examination regardless

of the patient's skin color. Detecting skin cancer at an early stage can increase the likelihood of successful treatment. Start by asking if the patient is concerned about any new lesions: "Have you noticed any changes in your skin? . . . your hair? . . . your nails?" "Have you had any growths? . . . sores? . . . lumps?" If the patient reports a new lesion, it is important to pursue the patient's personal and family history of skin cancer. Note the type, location, and date of any past skin cancer and ask about regular self-skin examination and use of sunscreen. Also ask "Has anyone in your family had a skin cancer removed? If so, who? Do you know what type of skin cancer—BCC, SCC, or melanoma?" Document the response even if the patient does not know which type and counsel the patient about skin cancer prevention.

See discussion of prevention of skin cancers in the Health Promotion and Counseling section, pp. 302–303.

Rashes and Itching (Pruritus)

A **rash** is a widespread eruption of lesions. For complaints of rash, ask about itching (*pruritus*), the most important symptom when assessing rashes. Does itching precede the rash or follow the rash? For itchy rashes, ask about seasonal allergies with itching and watery eyes, asthma, and atopic dermatitis, often accompanied by rash on the inside of the elbows and knees in childhood. Can the patient sleep all night or does itching wake up the patient? For rashes, it is important to find out what type of moisturizer or over-the-counter products have been applied.

Causes of generalized itching, without apparent rash, include dry skin; pregnancy; uremia; jaundice; lymphomas and leukemia; drug reactions; and, less commonly, polycythemia vera and thyroid disease.

Also ask about dry skin, which can cause itching and rash, especially in children with atopic dermatitis and older adults, due to loss of the natural moisture barrier in the epidermis.

Encourage use of moisturizers to replace the lost moisture barrier.²

Hair Loss and Nail Changes

Patients often report hair loss or nail changes spontaneously. For *hair loss*, ask if hair is thinning or shedding and, if so, where. If shedding, does the hair come out at the roots or break along the hair shafts? Ask about hair care practices like frequency of shampooing and use of dyes, chemical relaxers, or heating appliances. See [Table 10-8](#), pp. 322–324, for normal patterns of hair loss in men and women and counsel affected patients appropriately.

Be familiar with common nail changes such as onychomycosis, habit tic deformity, and melanonychia, shown in [Table 10-9](#), pp. 325–326.

The most common causes of diffuse hair thinning are male and female pattern baldness.

Hair shedding at the roots is common in telogen effluvium and alopecia areata. Hair breaks along the shaft suggest damage from hair care or tinea capitis.

DESCRIBING SKIN LESIONS

It is important to use specific terminology to describe skin lesions and rashes. Good descriptions include each of the following elements: number, size, color, shape, texture, primary lesion, location, and configuration.

For example, for seborrheic keratosis, examine this record: “Multiple 5-mm to 2-cm tan to brown, oval, stuck-on, flat-topped verrucous plaques on the back and abdomen, following skin tension lines.” Note the description of each element: *number*, multiple; *size*, 5 mm to 2 cm; *color*, tan to brown; *shape*, oval; *texture*, flat-topped verrucous; *primary lesion*, plaques; *location*, on the back and abdomen; and *configuration*, following skin tension lines.

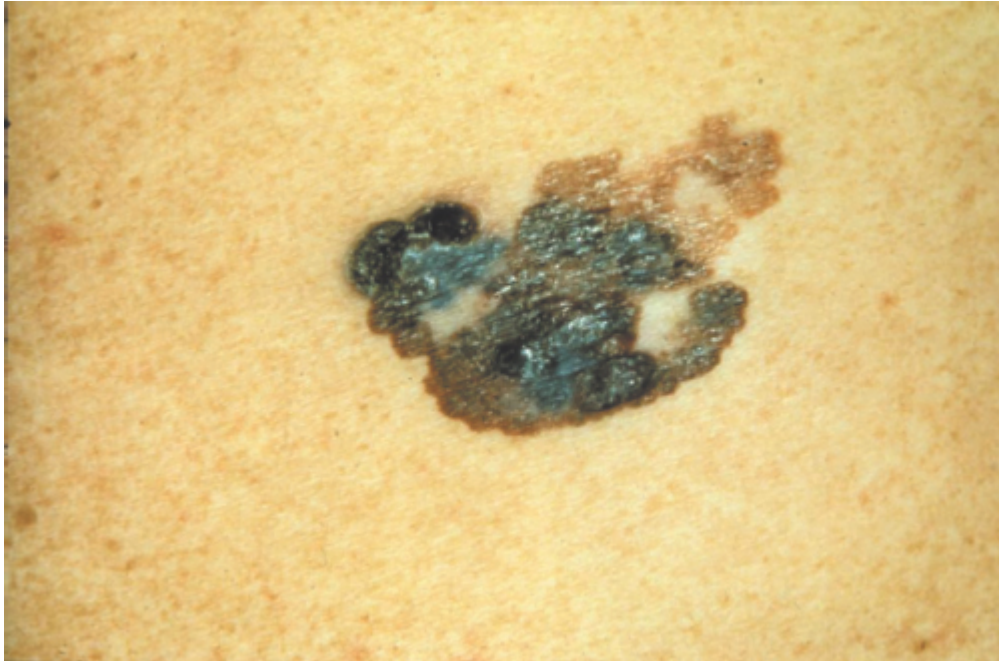

FIGURE 10-4. Melanoma with all the classic features of the ABCD method: Asymmetry, Border irregularity, Color variation, and Diameter >6 mm. (From DeVita VT, et al. *DeVita, Hellman, and Rosenberg's Cancer: Principles & Practice of Oncology*. 11th ed. Wolters Kluwer; 2019, Fig. 92.3, part c.)

When screening moles for melanomas, clinicians often describe these lesions using the ABCDE-EFG method (see [Box 10-4](#) and [Table 10-6](#)). A lesion is described as it relates to its: Asymmetry (of one side of mole compared to the other); Border irregularity especially if ragged, notched, or blurred; Color variations (more than two colors, especially blue-black, white, or red); Diameter >6 mm; Evolving or changing rapidly in size, symptoms, or morphology; Elevation; Firmness to palpation and; progressive Growing over several weeks.

Review the ABCDE-EFG method and photographs in [Box 10-4](#), pp. 303–304 and [Table 10-6](#), Brown Lesions: Melanoma and Its Mimics, pp. 316–319, which provide additional helpful identifiers and comparisons of benign brown lesions with melanoma ([Fig. 10-4](#)). Also see discussion of screening for skin cancers in the Health Promotion and Counseling section, pp. 301–305.

Primary Lesion

Primary skin lesions are those that develop as a direct result of, and therefore are most characteristic of, the disease process. Review the descriptions of these primary lesions so you can identify these in your patients (Figs. 10-5 to 10-13). Primary lesions are flat, raised, or fluid filled.

See Table 10-1, Describing Primary Skin Lesions: Flat, Raised, and Fluid-Filled, pp. 306–309; Table 10-2, Additional Primary Lesions: Pustules, Furuncles, Nodules, Cysts, Wheals, Burrows, pp. 310–311; and Table 10-3, Dermatology Safari: Benign Skin Lesions, p. 312. See Table 10-7, Vascular and Purpuric Lesions of the Skin, pp. 320–321.

A **macule** is a circumscribed flat area of change in color of the skin <1 cm in diameter.

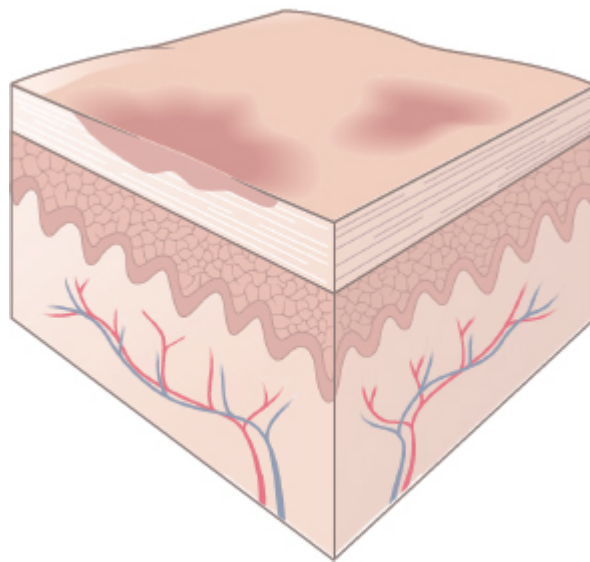

FIGURE 10-5. Macule. (Modified from Kronenberger J, Ledbetter J. *Lippincott Williams & Wilkins' Comprehensive Medical Assisting*. 5th ed. Wolters Kluwer; 2016; Fig. 28-2.)

Examples include freckles, flat moles, and port-wine stains and the rashes of rickettsial infections, rubella, and measles.³

A **patch** is a circumscribed flat area of change in color of the skin >1 cm in diameter.

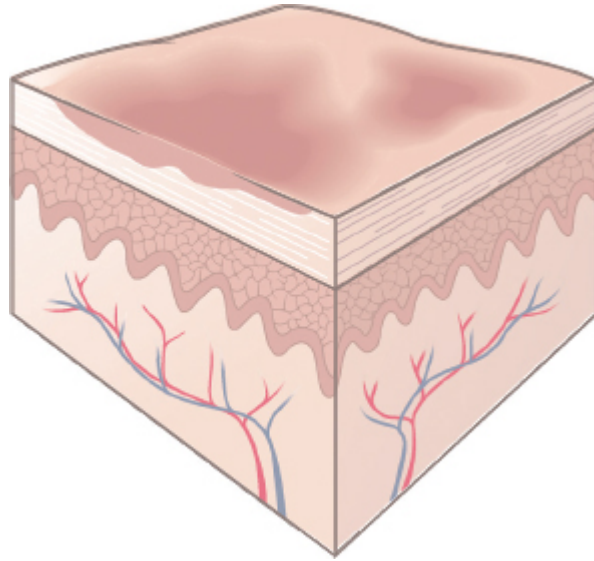

FIGURE 10-6. Patch. (Modified from Kronenberger J, Ledbetter J. *Lippincott Williams & Wilkins' Comprehensive Medical Assisting*. 5th ed. Wolters Kluwer; 2016, Fig. 28-2.)

A **papule** is a small solid elevation of the skin <1 cm in diameter.

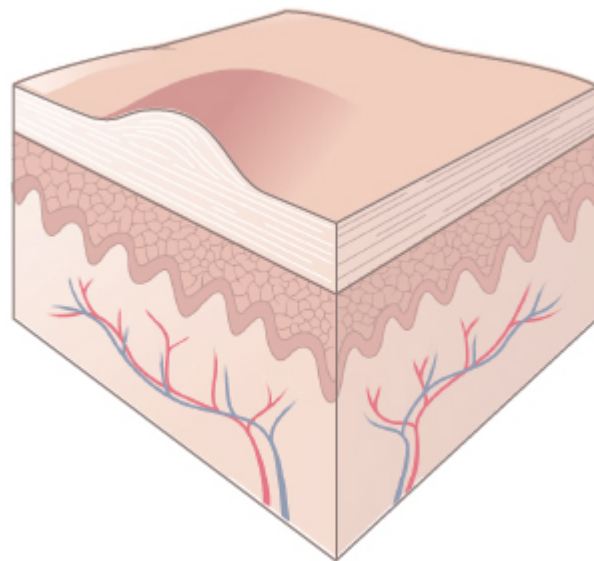

FIGURE 10-7. Papule. (Modified from Kronenberger J, Ledbetter J. *Lippincott Williams & Wilkins' Comprehensive Medical Assisting*. 5th ed. Wolters Kluwer; 2016, Fig. 28-2.)

Examples include nevi, warts, lichen planus, insect bites, seborrheic keratoses, actinic keratoses, some lesions of acne, and skin cancers.³

A **plaque** is a large flatter elevation of the skin, sometimes formed by papules coalescing.

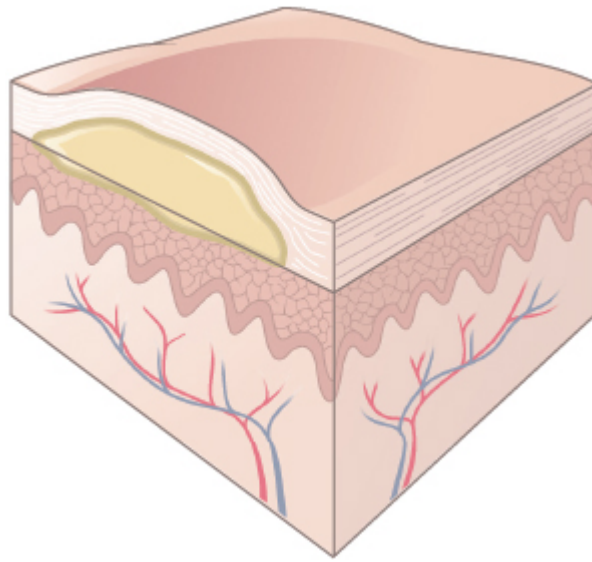

FIGURE 10-8. Plaque. (Modified from Kronenberger J, Ledbetter J. *Lippincott Williams & Wilkins' Comprehensive Medical Assisting*. 5th ed. Wolters Kluwer; 2016, Fig. 28-2.)

Lesions of psoriasis and granuloma annulare commonly form plaques.³

A **nodule** is a solid elevation of the skin >1 cm in diameter that usually extends into the deeper skin layers.

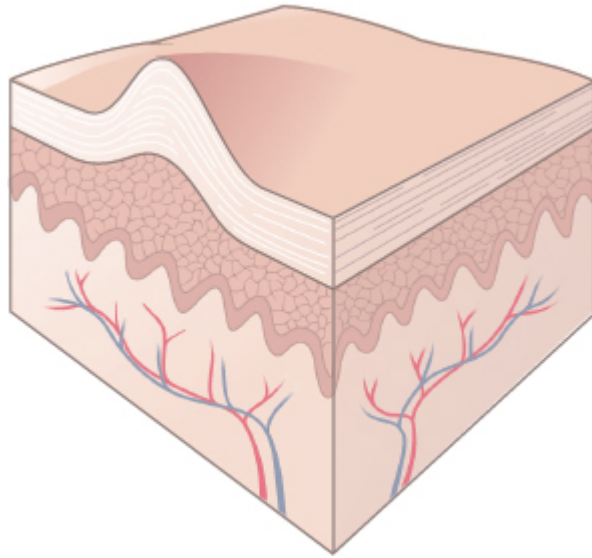

FIGURE 10-9. Nodule. (Modified from Kronenberger J, Ledbetter J. *Lippincott Williams & Wilkins' Comprehensive Medical Assisting*. 5th ed. Wolters Kluwer; 2016, Fig. 28-2.)

Examples include cysts, lipomas, and fibromas.³

A **pustule** is a small circumscribed elevation of the epidermis filled with purulent fluid.

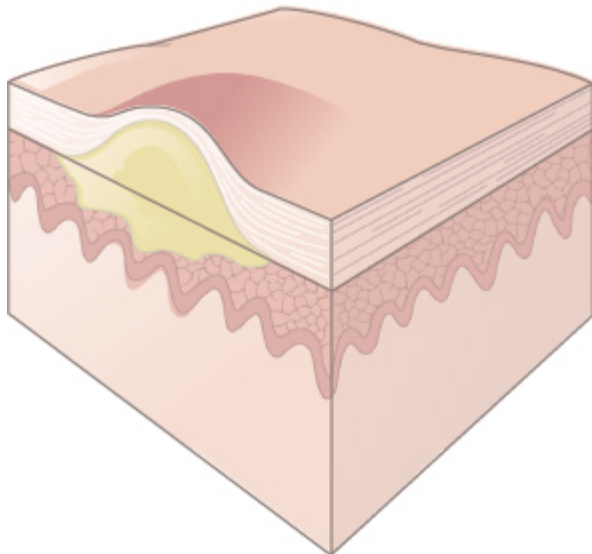

FIGURE 10-10. Pustule. (Modified from Kronenberger J, Ledbetter J. *Lippincott Williams & Wilkins' Comprehensive Medical Assisting*. 5th ed. Wolters Kluwer; 2016, Fig. 28-2.)

Pustules are common in bacterial infections and folliculitis.³

A **vesicle** is a small circumscribed elevation of the epidermis containing clear fluid <1 cm in diameter.

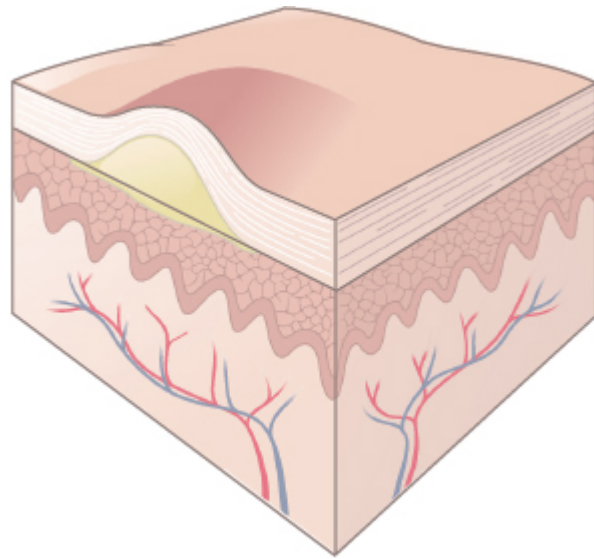

FIGURE 10-11. Vesicle. (Modified from Kronenberger J, Ledbetter J. *Lippincott Williams & Wilkins' Comprehensive Medical Assisting*. 5th ed. Wolters Kluwer; 2016, Fig. 28-2.)

Vesicles are characteristic of herpes infections, acute allergic contact dermatitis, and some autoimmune blistering disorders such as dermatitis herpetiformis.³

A **bulla** is a circumscribed elevation of the epidermis containing clear fluid >1 cm in diameter.

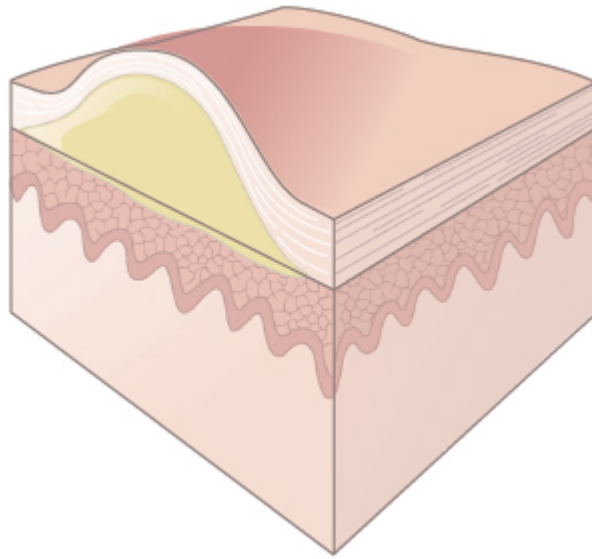

FIGURE 10-12. Bulla. (Modified from Kronenberger J, Ledbetter J. *Lippincott Williams & Wilkins' Comprehensive Medical Assisting*. 5th ed. Wolters Kluwer; 2016, Fig. 28-2.)

Classic autoimmune bullous diseases include pemphigus vulgaris and bullous pemphigoid.³

A **wheal** is a circumscribed, raised lesion consisting of dermal edema and is also known as *hives* or *urticaria*. Wheals typically last <24 hours.

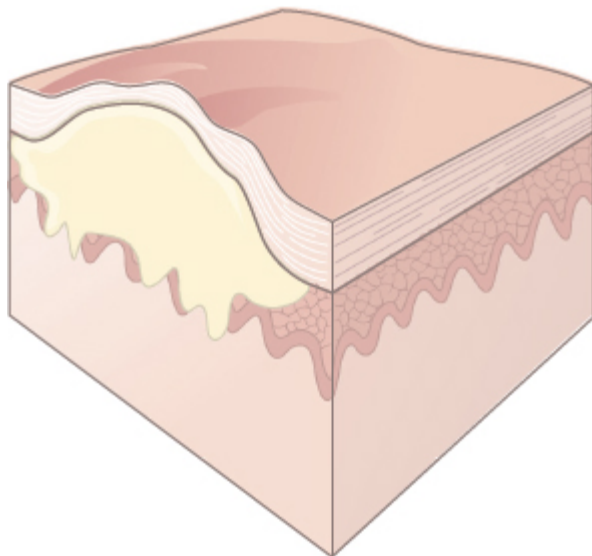

FIGURE 10-13. Wheal. (Modified from Kronenberger J, Ledbetter J. *Lippincott Williams & Wilkins' Comprehensive Medical Assisting*. 5th ed. Wolters Kluwer; 2016, Fig. 28-2.)

Wheals are a common manifestation of hypersensitivity to drugs; stings or bites; autoimmunity; and, less commonly, physical stimuli including temperature, pressure, and sunlight.³

Other primary lesions include **erosions** (loss of epidermal or mucosal epithelium), **ulcers** (deeper loss of the epidermis and at least the upper dermis), **petechiae** (nonblanchable punctate foci of hemorrhage), **purpura** (nonblanchable, raised and palpable), and **ecchymoses** (nonblanchable, larger areas or purpura).

Size

Measure with a ruler in millimeters or centimeters. For oval lesions, measure in the long axis, then perpendicular to the axis.

Number

Lesions can be solitary (single) or multiple. If multiple, record how many. Also consider estimating the total number of the type of lesion you are describing.

Distribution

Distribution refers to how the skin lesions are scattered or spread out. It is important to note if particular body parts are affected (e.g., palms or soles, scalp, mucosal membranes, flexures or skin folds, extensor surfaces); whether distribution is random or patterned, symmetric or asymmetric and whether the lesions are confined to sun-exposed or in protected skin. Be as specific as possible. For single lesions, measure their distance from other landmarks (e.g., 1 cm lateral to left oral commissure).

Psoriasis frequently affects the scalp, extensor surfaces of the elbows and knees, umbilicus, and the gluteal cleft.

Lichen planus frequently arises on the wrists, forearms, genitals, and lower legs.

Vitiligo may be patchy and isolated or may group around the distal extremities and face, particularly around the eyes and

mouth.

Discoid lupus erythematosus has characteristic lesions on sun-exposed skin of the face, especially the forehead, nose, and the ear.

Hidradenitis suppurativa involves skin containing a high density of apocrine glands, including the axillae, groin, and under the breasts.

Configuration

Configuration is the shape of single lesions and the arrangement of groups of lesions. Some descriptive terms to learn are *linear* or *striate* (straight line); *annular* (ring-like, with central clearing); *nummular* or *discoid* (coin-shaped, no central clearing); *target*, *bull's eye*, or *iris* (rings with central duskiness); and *serpiginous* or *gyrate* (having linear, branched, and curving elements).

Examples are herpes zoster with unilateral and dermatomal vesicles; herpes simplex, with grouped vesicles or pustules on an erythematous base; tinea pedis with annular lesions; and poison ivy allergic contact dermatitis with linear lesions.

Texture

Palpate the lesion to see if it is smooth, fleshy, *verrucous* or warty, or scaly (fine, keratotic, or greasy scale).

Scaling can be greasy, like seborrheic dermatitis or seborrheic keratoses, dry and fine like tinea pedis, or hard and keratotic like actinic keratoses or SCC.

Color

Use your imagination and be creative. Refer to a color wheel, if needed. There are many shades of tan and brown, but start with tan, light brown, and dark brown if you are having trouble.

Blanchable lesions are erythematous and suggest inflammation. Nonblanching lesions such as petechiae, purpura, and vascular structures (cherry angiomas, vascular malformations) are not erythematous, but rather bright red, purple, or violaceous. They are nonblanching because blood has extravasated out from the capillaries into the surrounding tissues.

- Use “skin-colored” to describe a lesion that is the same shade as the patient’s skin.
- Other common colors are black, orange, yellow, and purple and shades of blue, silver, and gray.
- For red lesions or rashes (**erythema**), blanch the lesion by pressing it firmly with your finger or a glass slide to see if the redness temporarily lightens then refills.

See Tables 10-4 to 10-6 for rough, pink, and brown lesions and their mimics, pp. 313–319.

See Table 10-7, Vascular and Purpuric Lesions of the Skin, pp. 320–321.

PHYSICAL EXAMINATION: GENERAL APPROACH

When skin lesions are seen, inspect and palpate all lesions. Learn to describe each lesion accurately, using the terminology specified previously. Changing moles, a history of skin cancer, and other risk factors all warrant a full-body skin examination.

Lighting, Equipment, and Dermoscopy

Make sure there is adequate lighting. Good overhead ambient lighting or natural light from windows is usually adequate. You may wish to add a strong light source if the room is dark. You will also need a small ruler or tape measure. In addition, a small magnifying glass allows you to examine

lesions more closely. These tools help you document important features of skin lesions, such as size, shape, color, and texture.

The use of a **dermoscope** is an increasingly useful office practice for deciding whether a melanocytic lesion is benign or malignant. This handheld device provides cross-polarized or unpolarized light to visualize patterns of pigmentation or vascular structures (Fig. 10-14).

With adequate clinician training, use of dermoscopy improves the sensitivity and specificity of differentiating melanomas from benign lesions.^{4,5}



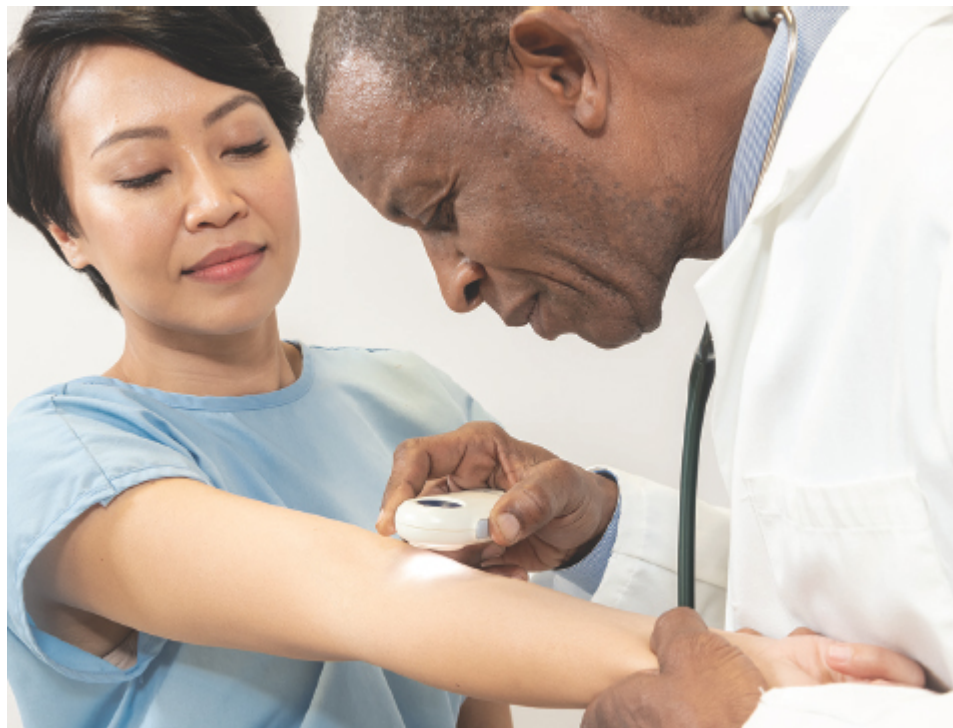

FIGURE 10-14. Using a dermoscope to examine skin lesions.

Patient Gown

Ask the patient to change into a gown with the opening in the back and clothes removed except for underwear (Fig. 10-15). This is the first requirement for the skin examination. Ask permission to expose the area to be examined before moving the gown to see each area. You may say, “I’d like to separate the gown to look at your back now. Is that okay?” Do this for

every part of the body. Also ask if the patient would like to have a chaperone present, especially when examination of the genital areas is anticipated.



FIGURE 10-15. The patient gown should open in the back.

Handwashing

Before beginning the examination, cleanse your hands thoroughly. It is important for you to palpate lesions for texture, firmness, and scaliness. Because frequent handwashing increases the risk of irritant contact dermatitis, dermatologists recommend using hand sanitizers, which are less drying than soap and water. Explain to the patient that cleansing your hands ensures hygiene and an optimal examination. It is best to restrict use of gloves to touching wounds rather than throughout the examination so that the patient feels accepted. The power of professional and caring human touch can be therapeutic, especially for patients with stigmatizing diseases like psoriasis and HIV.

See section on Universal Precautions in Chapter 4, pp. 122–123.

TECHNIQUES OF EXAMINATION

Key Components of the Full-Body Skin Examination

Patient Position—Seated

- Inspect the hair and scalp (distribution, texture, and quantity).
- Inspect the head and neck, including forehead, eyebrows, eyelids, eyelashes, conjunctivae, sclerae, nose, ears, cheeks, lips, oral cavity, chin, and beard.
- Inspect the upper back.
- Inspect the shoulders, arms, and hands including palpation of fingernails.
- Inspect the chest and abdomen.
- Inspect the anterior thighs and legs.
- Inspect the feet and toes including soles, interdigital areas, and toenails.

Patient Position—Standing

- Inspect the lower back.
- Inspect the posterior thighs and legs.
- Inspect the breasts, axillae, and genitalia including axillary and pubic hair.

Alternative positioning is having the patient supine then prone. The systematic flow of examination from head to foot anteriorly to posteriorly remains.

Standard Technique: Patient Position—Seated Then Standing

Choose one of two patient positions for performing the full-body skin examination. The patient can be seated or can lie supine, then prone. **Plan to examine the skin in the same order every time, so you are less likely to skip part of the examination.** With the *patient seated* on the examining table, stand in front of the patient and adjust the table to a comfortable height. Start by examining the *hair* and *scalp* (Fig. 10-16). Note the distribution, texture, and

quantity of hair. Then, using your fingers or a cotton-tipped applicator, separate the hair to examine the scalp from one side to the other.



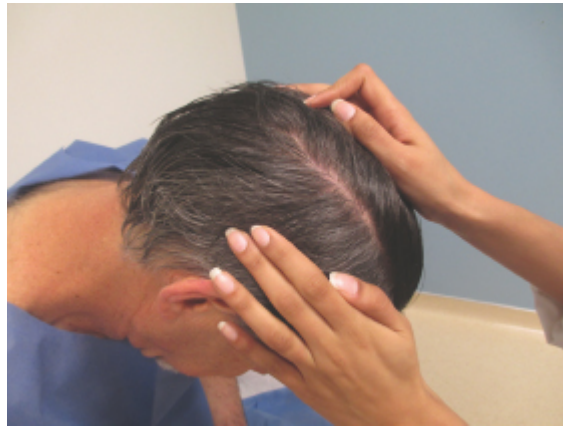

FIGURE 10-16. Parting the hair to expose the scalp.

Alopecia, or hair loss, can be diffuse, patchy, or total. Male and female pattern hair loss are normal with aging. Focal patches may be lost suddenly in alopecia areata.⁶ Refer scarring alopecia to a dermatologist.

Sparse hair is seen in hypothyroidism; fine, silky hair in hyperthyroidism. See [Table 10-8, Hair Loss](#), pp. 322–324.

Now inspect the *head* and *neck*, including the forehead, eyes (including eyelids, conjunctivae, and sclerae), nose, ears, cheeks, lips, oral cavity, and chin (Figs. 10-17 to 10-19). Examination should also include inspection of terminal hair of the eyebrows, eyelashes, and beard.

Look for signs of BCC on the face. See [Table 10-5, Pink Lesions: Basal Cell Carcinoma and Its Mimics](#), pp. 314–315.



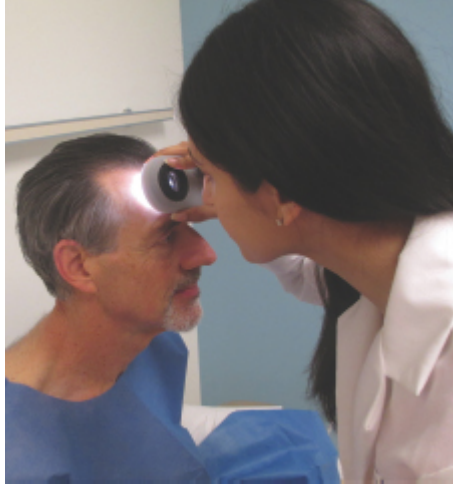

FIGURE 10-17. Inspecting a lesion in the forehead with a dermoscope.



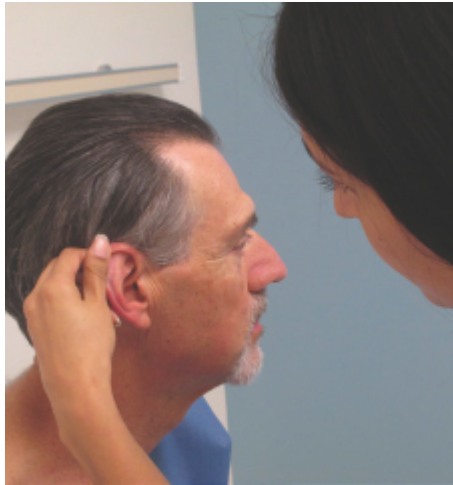

FIGURE 10-18. Inspecting the face and ears.



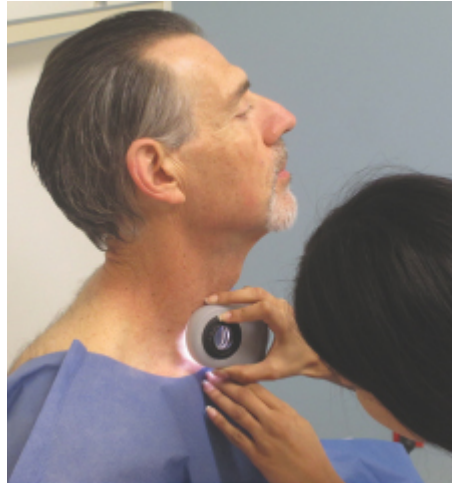

FIGURE 10-19. Inspecting an anterior neck lesion with a dermoscope.

Now ask the patient to lean forward, ask permission before opening the gown, and then inspect the *upper back* (Fig. 10-20).



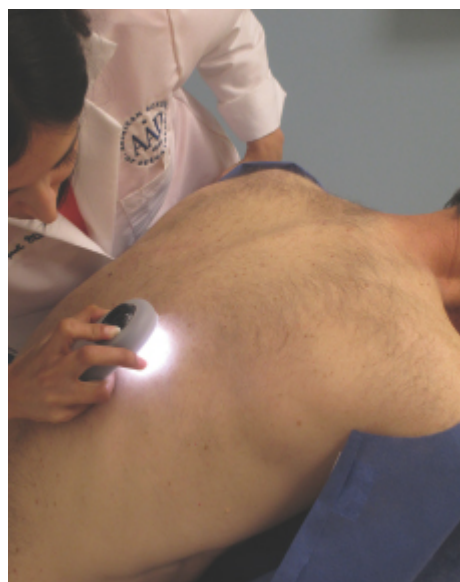

FIGURE 10-20. Inspecting a lesion in the back with the patient leaning forward.

Now inspect the *shoulders, arms, and hands* (Fig. 10-21). Inspect and palpate the *fingernails* (Fig. 10-22). Note their color, shape, and any lesions. Longitudinal bands of pigment are normal in people with darker skin.

See Table 10-9, Findings in or Near the Nails, pp. 325–326.

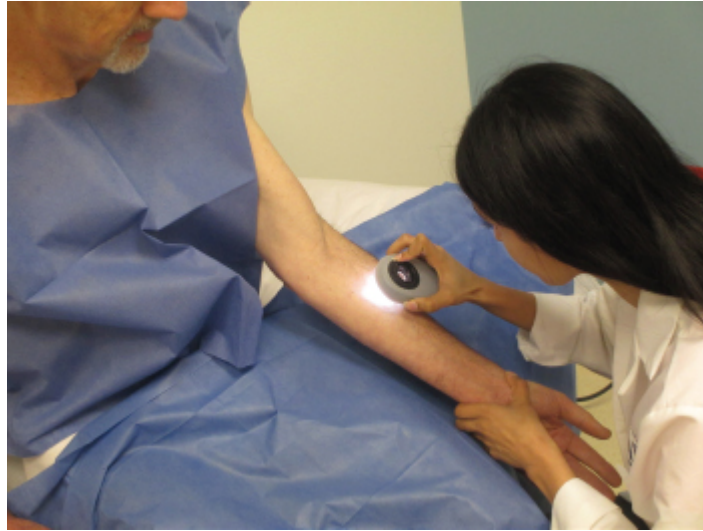

FIGURE 10-21. Inspecting an arm lesion with a dermoscope.



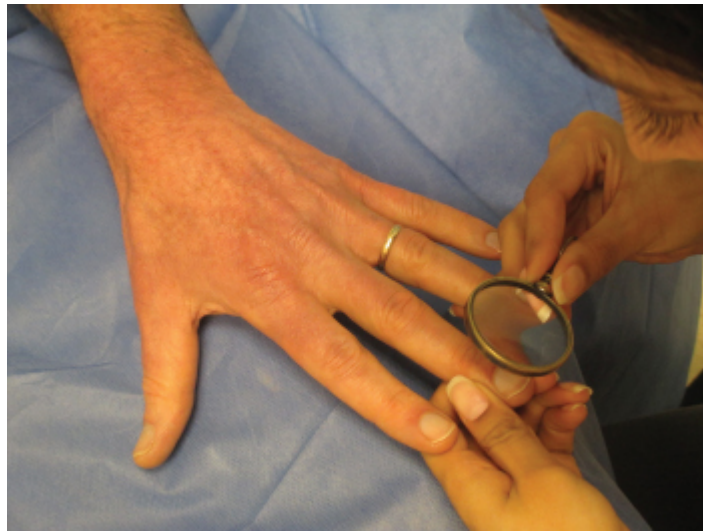

FIGURE 10-22. Inspecting the hands with a magnifying lens and palpating the fingernails.

Now inspect the *chest* and *abdomen* (Fig. 10-23), preparing the patient by saying, “Let’s look at your upper chest and then your stomach area.” The patient will generally help by lowering or raising the gown to expose these areas and covering up when you are finished (Fig. 10-24). You may want to inspect the *axillae* at this point or integrate them later in the examination of the *breasts* in a female patient.



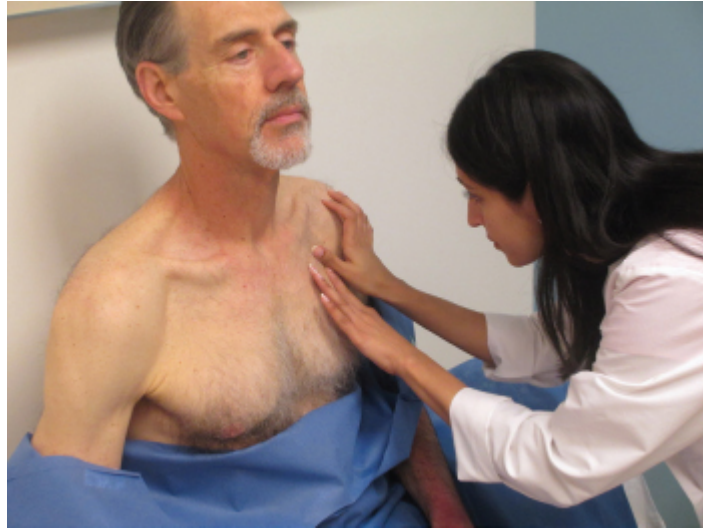

FIGURE 10-23. Inspecting the anterior chest.



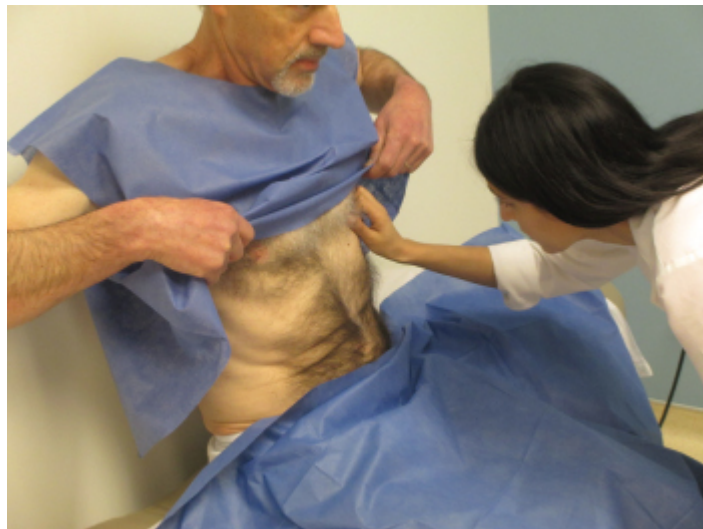

FIGURE 10-24. Inspecting the abdomen.

Now let the patient know that you will be inspecting the *anterior thighs* and *legs* (Fig. 10-25). You and the patient can work together to expose the skin in these areas, moving down to the *feet* and *toes* (Fig. 10-26). Inspect and palpate the *toenails*, and inspect the *soles* and areas between the toes (Figs. 10-27 and 10-28).



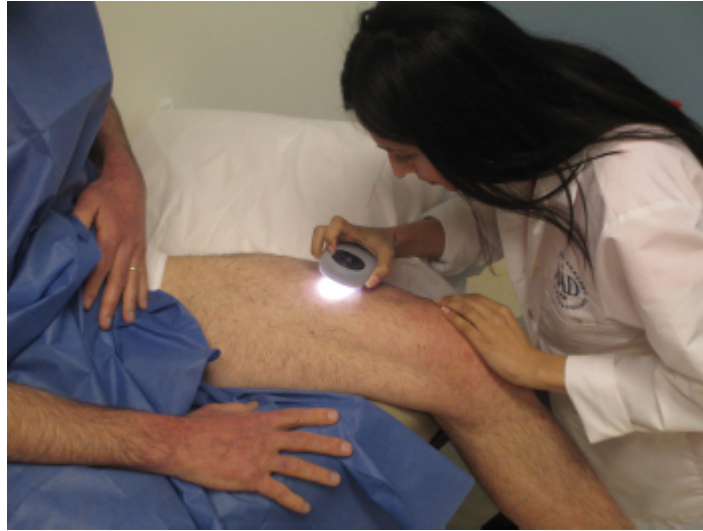

FIGURE 10-25. Inspecting a thigh lesion with a dermoscope.



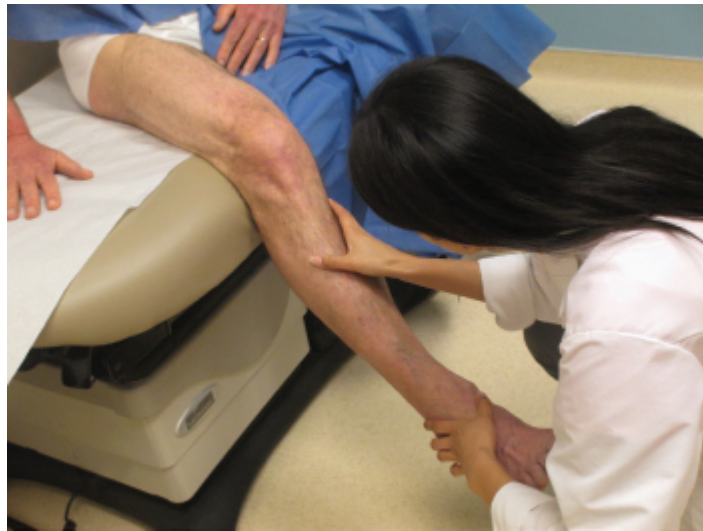

FIGURE 10-26. Inspecting the anterior legs.



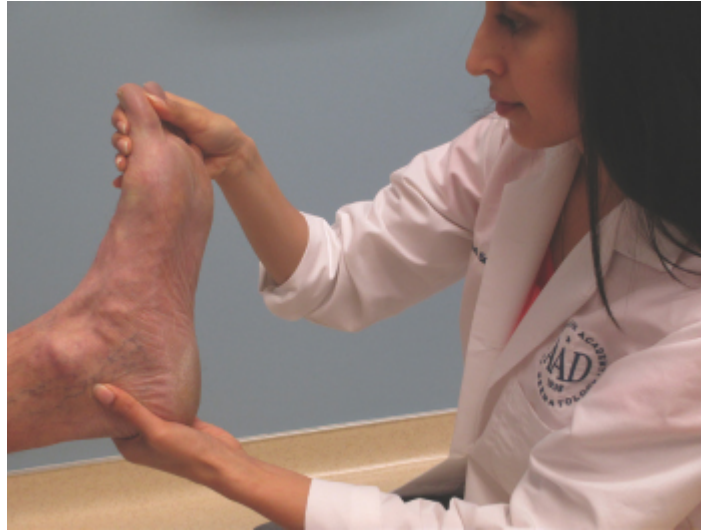

FIGURE 10-27. Inspecting the soles and heels of the feet.



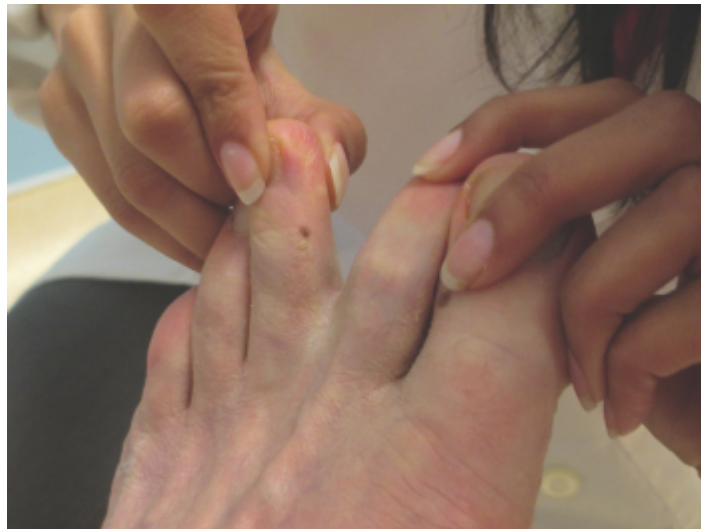

FIGURE 10-28. Inspecting the interdigital areas between toes.

Now ask the patient to stand so that you can inspect the *lower back* and *posterior legs* (Figs. 10-29 and 10-30). If needed, ask the patient to uncover the buttocks (Fig. 10-31). Examination of the *breasts* and *genitalia* may be saved for last. These examinations are described in other chapters. Remember to consider patient comfort, modesty, and use of a chaperone during these examinations. Examination should also include inspection of the *axilla* and hair in the *pubic area*.

See Chapter 18, Breasts and Axillae, pp. 597–604; Chapter 20, Male Genitalia, pp. 677–678; and Chapter 21, Female Genitalia,

pp. 697–701.



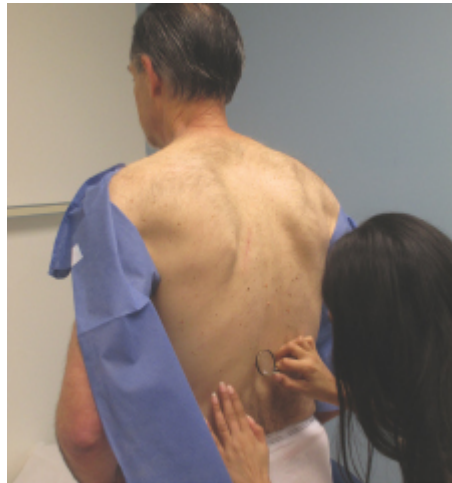

FIGURE 10-29. Inspecting lower back with the patient standing.



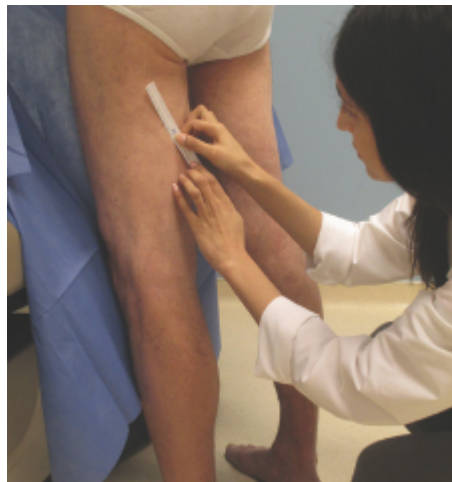

FIGURE 10-30. Determining the size of a lesion with a tape measure in the posterior thigh.



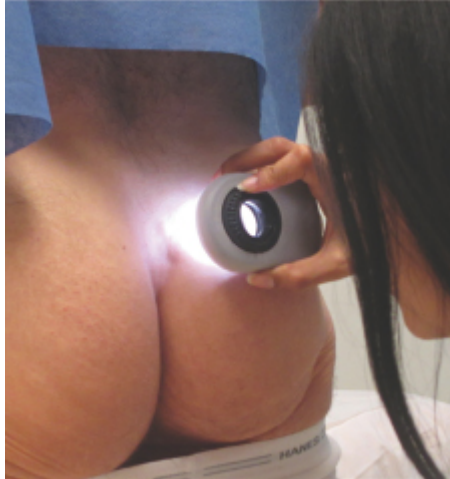

FIGURE 10-31. Inspecting a lesion in the gluteal area.

Alternative Technique: Patient Position—Supine Then Prone

Some clinicians prefer this positioning for more thorough examinations, although patients may feel it is more “clinical.” Practice and feedback from patients will give you a sense of patient preferences. Start with the patient *supine*, lying flat on the examination table. As with the seated position, start by inspecting the *scalp*, *face*, and *anterior neck*. Next, move to the *shoulders*, *arms*, and *hands*; then to the *chest* and *abdomen*; *anterior thighs*; and *lower legs*, *feet*, and, if appropriate, the *genitalia*. As noted previously, ask permission when moving the gown to expose different areas, and explain which areas you will be examining next so that the patient feels more involved in the examination.

Now ask the patient to turn over to the *prone* position, lying face down. Look at the *posterior scalp*, *posterior neck*, *back*, *posterior thighs*, *legs*, *soles of the feet*, and *buttocks* (if appropriate).

Integrated Skin Examinations

Try to integrate aspects of the full-body skin examination into your routine physical examination. Integrating the skin examination into your general physical examination provides an important opportunity to look for melanomas and other skin cancers, especially in areas patients find hard to see, such as the back and posterior legs. It will also save you time and

contribute to earlier detection of skin cancers, when they are easier to treat. Begin implementing this approach early in your training on each patient you examine, whether on an outpatient or inpatient basis. **Instead of documenting what is not present on the skin, document what is present.** This is the best way to learn to distinguish normal skin lesions from abnormal lesions and potential skin cancers. As noted earlier, systemic illnesses have also many associated skin manifestations.

See Table 10-10, Systemic Illnesses and Associated Skin Findings, pp. 327–328.

For example, you can pursue an *integrated skin examination*:

- When examining the head and neck. Remember to inspect closely for skin cancers as well as common benign lesions such as acne, which can become scarring.

See Table 10-11, Acne Vulgaris: Primary and Secondary Lesions, p. 329.

- When examining the sun-exposed areas that are readily accessible such as the arms and hands, look for sun damage, actinic keratoses, and SCCs as well as normal findings. Educate the patient about such findings as solar lentigines and seborrheic keratoses.

See Table 10-12, Signs of Sun Damage, p. 330.

- When auscultating the lungs posteriorly, remove the shirt or open the gown and fully inspect the back for normal moles versus possible melanomas.

See Risk Factors for Melanoma on p. 301.

SPECIAL TECHNIQUES

Patient Instructions for the Skin Self-Examination

The American Academy of Dermatology (AAD) recommends regular self-examination of the skin using the techniques illustrated in **Box 10-1**. The patient will need a full-length mirror, a handheld mirror, and a well-lit room

that provides privacy. Teach the patient the *ABCDE-EFG method* for assessing moles. Help them to identify melanomas by looking at photographs of benign and malignant nevi on easy-to-access websites, handouts, or tables in this chapter.

Review the ABCDE-EFG criteria on pp. 303–304.

Box 10-1. Patient Instructions for Skin Self-Examination



Examine your body front and back in the mirror, then look at right and left sides with your arms raised.



Bend elbows and look carefully at forearms, underarms, and palms.



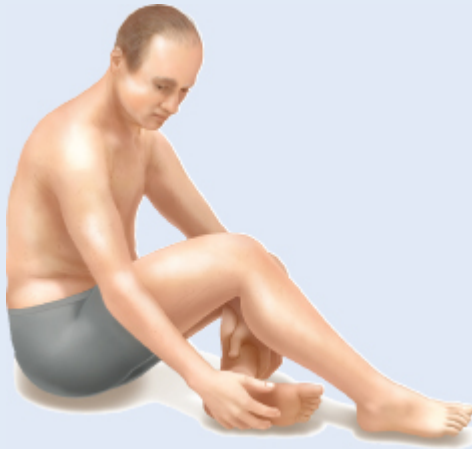

Look at the backs of your legs and feet, the spaces between your toes, and the soles.



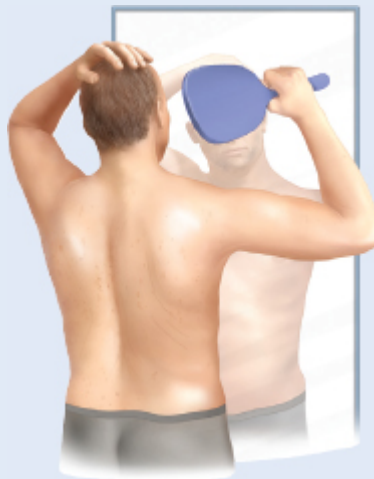

Examine the back of your neck and scalp with a hand mirror. Part hair for a closer look.



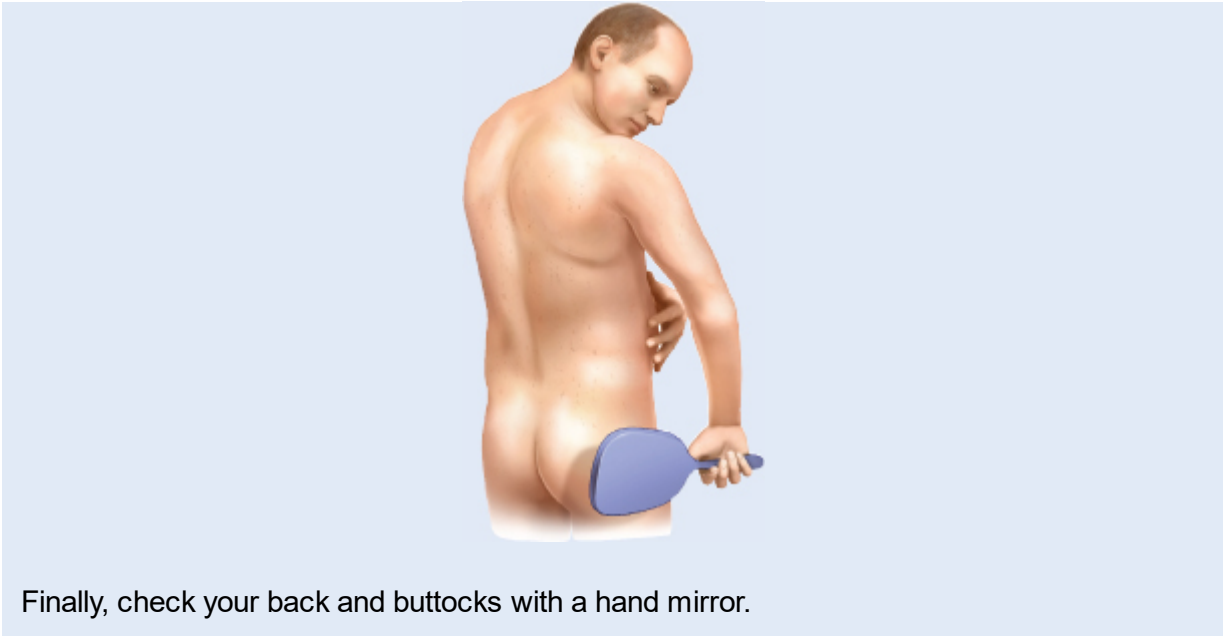

Finally, check your back and buttocks with a hand mirror.

Examining the Patient with Hair Loss

Based on the patient's history, start by examining the hair to determine the overall pattern of hair loss or hair thinning. Inspect the *scalp* for erythema, scaling, pustules, tenderness, bogginess, and scarring. Look at the width of the hair part in various sections of the scalp.

To examine the hair for shedding from the roots, perform a *hair pull test* by gently grasping 50 to 60 hairs with your thumb and index and middle fingers, pulling firmly away from the scalp (Fig. 10-32). If all the hairs have telogen bulbs, the most likely diagnosis is *telogen effluvium*.

To examine the hair for fragility, perform the *tug test* by holding a group of hairs in one hand, pulling along the hair shafts with the other (Fig. 10-33); if any hairs break, it is abnormal. Most (97%) hair loss is nonscarring, but any scarring, namely shiny spots without any hair follicles on close examination with a magnifying glass, should prompt referral to dermatology for scalp biopsy.

Possible internal causes of diffuse nonscarring hair shedding in young women are iron deficiency anemia and hyper- or hypothyroidism.



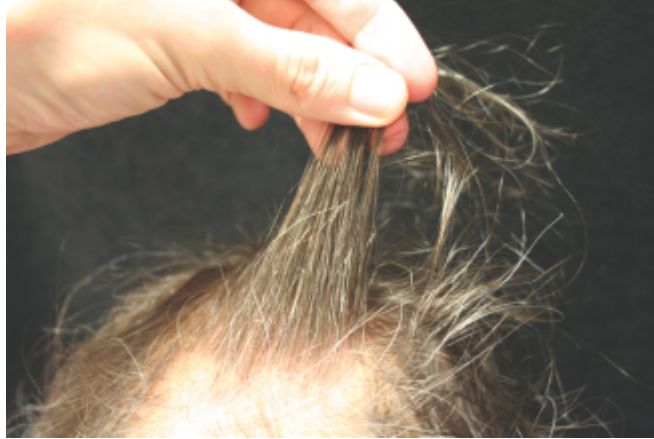

FIGURE 10-32. Examining the hair for shredding from the roots (hair pull test).



FIGURE 10-33. Examining the hair for fragility (tug test).

Evaluating the Bedbound Patient

People confined to bed, especially when they are emaciated, elderly, or neurologically impaired, are particularly susceptible to skin damage and ulceration. **Pressure injuries** or **ulcers** result from sustained compression that obliterates arteriolar and capillary blood flow to the skin and from shear forces created by body movements. When a person slides down in bed from a partially sitting position, for example, or is dragged rather than lifted up after being supine, rough movement can distort the soft tissues of the buttocks and close off the arteries and arterioles. Friction and moisture further increase the risk of abrasions and sores. Pressure injuries are classified and described through the use of staging systems that describe the extent of tissue

loss and the physical appearance of the injury caused by pressure and/or shear (Box 10-2).

Local redness of the skin warns of impending necrosis, although some deep pressure sores develop without antecedent redness.

Fever, chills, and pain suggest underlying osteomyelitis.

See Table 10-13, Pressure Injuries, pp. 331–332.

Assess every susceptible patient by carefully inspecting the skin that overlies the sacrum, buttocks, greater trochanters, knees, and heels. Roll the patient onto one side to best see the low back and gluteal area. Inspect closely for skin breaks and injuries. Any pressure injuries should be thoroughly inspected for signs of infection (drainage, odor, cellulitis, or necrosis).

Box 10-2. Revised Pressure Injury Staging System⁶

The new revised staging system uses the term *injury* instead of *ulcer* and denotes stages using Arabic numerals rather than Roman numerals (Fig. 10-34).

- **Stage 1:** Intact skin with a localized area of nonblanchable erythema, which may appear differently in darkly pigmented skin.
- **Stage 2:** Partial-thickness loss of skin with exposed dermis
- **Stage 3:** Full-thickness skin loss, in which adipose (fat) is visible in the ulcer and granulation tissue and rolled wound edges, is often present.
- **Stage 4:** Full-thickness skin and tissue loss with exposed or directly palpable fascia, muscle, tendon, ligament, cartilage, or bone in the ulcer.
- **Unstageable:** Full-thickness skin and tissue loss in which the extent of tissue damage within the ulcer cannot be confirmed because it is obscured by **slough** or **eschar**.
- **Deep tissue pressure injury:** Persistent nonblanchable deep red, maroon, or purple discoloration.

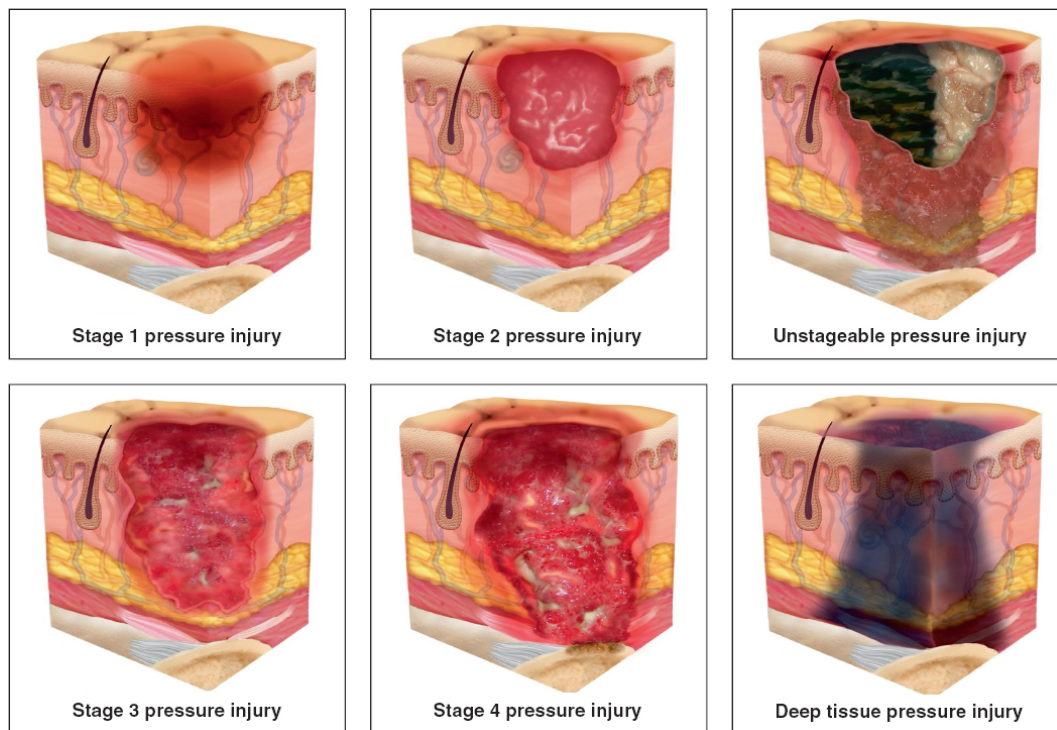

FIGURE 10-34. Pressure injury stages. (Modified from Nettina SM. *Lippincott Manual of Nursing Practice*. 11th ed. Wolters Kluwer; 2019, Fig. 9-3.)

RECORDING YOUR FINDINGS

Note that initially you may use sentences to describe your findings; later you will use phrases. The examples below contain phrases appropriate for most write-ups.

For more details about this terminology, turn to *Techniques of Examination*, pp. 292–296.

Use specific terms to describe skin lesions and rashes, including:

- *Number*—solitary or multiple; estimate of total number
- *Size*—measured in millimeters or centimeters
- *Color*—including erythematous if blanching; if nonblanching, vascular-like cherry angiomas and vascular malformations, petechiae, or purpura
- *Shape*—circular, oval, annular, nummular, or polygonal

- *Texture*—smooth, fleshy, verrucous or warty, keratotic; greasy if scaling
- *Primary lesion*—flat, a macule or patch; raised, a papule or plaque; or fluid filled, a vesicle or bulla (may also be erosions, ulcers, nodules, ecchymoses, petechiae, and palpable purpura)
- *Distribution/Location*—including measured distance from other landmarks
- *Configuration*—grouped, annular, linear

Recording the Skin, Hair, and Nails Examination

“Skin warm and dry. Nails without clubbing or cyanosis. Approximately 20 brown, round macules on upper back, chest, and arms; are all symmetric in pigmentation, none suspicious. No rash, petechiae, or ecchymoses.”

OR

“Marked facial pallor, and circumoral cyanosis. Palms cold and moist. Cyanosis in nail beds of fingers and toes. Numerous palpable purpura on lower legs bilaterally.”

OR

“Scattered stuck-on verrucous plaques on back and abdomen. More than 30 small round brown macules with symmetric pigmentation on back, chest, and arms. Single 1.2 × 1.6 cm asymmetric dark brown and black plaque with erythematous, uneven border, on left upper arm.”

OR

“Facial plethora. Skin icteric. Many telangiectatic mats on chest and abdomen. Single 5-mm pearly papule with rolled border on left zygomatic cheek. Nails with clubbing but no cyanosis.”

These are normal nevi and perfusion without any rashes or suspicious lesions.

These findings suggest central cyanosis and vasculitis.

These findings suggest normal seborrheic keratoses and benign nevi, but also a possible malignant melanoma.

These findings suggest probable end-stage liver disease and incidental BCC.

HEALTH PROMOTION AND COUNSELING: EVIDENCE AND RECOMMENDATIONS

Important Topics for Health Promotion and Counseling

- Skin cancer prevention
- Skin cancer screening including melanoma

Epidemiology

Skin cancers are the most commonly diagnosed cancers in Americans, with a lifetime risk estimated to be about one in five.⁹ The most common skin cancer is BCC, followed by SCC, and then **melanoma**. More than 3 million Americans are diagnosed each year with a nonmelanoma skin cancer,¹⁰ and an estimated 91,270 were diagnosed with melanoma in 2018.¹¹ Melanoma is the fifth most frequently diagnosed cancer in men and the sixth most frequently diagnosed cancer in women. The estimated lifetime risk of being diagnosed with melanoma is 1 in 44 (2.3%), with the highest risk in whites, followed by Hispanics, and then African Americans.¹² Nonmelanoma skin cancers are rarely fatal, causing only about 2,000 deaths each year.¹⁰ Although melanoma accounts for just 1% of skin cancers, it is the most lethal, causing an estimated 9,320 deaths in 2018.

For discussion and examples of types of skin cancers, turn to [Table 10-4](#), Rough Lesions: Actinic Keratoses, Squamous Cell Carcinoma, and Their Mimics on p. 313, [Table 10-5](#), Pink Lesions: Basal Cell Carcinoma and Its Mimics, pp. 314–315, and [Table 10-6](#), Brown Lesions: Melanoma and Its Mimics, pp. 316–319.

Sun and ultraviolet (UV) radiation exposure are the strongest risk factors for developing nonmelanoma skin cancer.¹³ People who tan poorly or freckle or burn easily with sun exposure are most at risk; other risk factors include receiving immunosuppressive therapy for organ transplants and arsenic exposure. Melanoma risk factors are listed in [Box 10-3](#). The *Melanoma Risk Assessment Tool*, developed by the National Cancer Institute, is available at <http://www.cancer.gov/melanomarisktool>. This tool assesses an individual's 5-year risk of developing melanoma based on geographic location, gender, race, age, history of blistering sunburns, complexion, number and size of moles, freckling, and sun damage. The tool is not intended for patients with a personal history of skin cancer or a family history of melanoma.

Box 10-3. Risk Factors for Melanoma

- Personal or family history of previous melanoma
- ≥50 common moles
- Atypical or large moles, especially if dysplastic
- Red or light hair
- *Solar lentigines* (acquired brown macules on sun-exposed areas)
- Freckles (inherited brown macules)
- Ultraviolet radiation from heavy sun exposure, sunlamps, or tanning booths
- Light eye or skin color, especially skin that freckles or burns easily
- Severe blistering sunburns in childhood
- Immunosuppression from human immunodeficiency virus (HIV) or from chemotherapy
- Personal history of nonmelanoma skin cancer

Skin Cancer Prevention

Avoiding Ultraviolet Radiation and Tanning Beds.

Increasing lifetime sun exposure correlates directly with increasing risk of skin cancer. Intermittent sun exposure appears to be more harmful than chronic exposure, particularly during childhood and adolescence.¹³ [The best](#)

defense against skin cancer is to avoid UV radiation exposure by limiting time in the sun, avoiding midday sun, using sunscreen, and wearing sun-protective clothing with long sleeves and hats with wide brims. Advise patients to avoid indoor tanning, especially children, teens, and young adults.

Signs of chronic sun damage include numerous *solar lentigines* on the shoulders and upper back, many melanocytic nevi, solar elastosis (yellow, thickened skin with bumps, wrinkles, or furrowing), cutis rhomboidalis nuchae (leathery thickened skin on the posterior neck), and actinic purpura. See Table 10-12, Signs of Sun Damage, on p. 330.

The International Agency for Research on Cancer has classified UV-emitting tanning devices as “carcinogenic to humans.”¹⁴ Ever use of sunbeds is associated with an increased risk for all skin cancers, particularly among those using sunbeds before age 35, and the risk for melanoma increases with each additional tanning session.¹⁵ The U.S. Preventive Services Task Force (USPSTF) has issued a grade B recommendation supporting behavioral counseling to minimize UV radiation exposure in fair-skinned persons aged 6 months to 24 years.¹⁶ The USPSTF suggested considering risk factors for skin cancer in selectively counseling fair-skinned adults older than age 24 (grade C).

Use of indoor tanning beds, especially before age 35 years, increases risk of melanoma by as much as 75%.

Regular Use of Sunscreen.

A randomized trial in Queensland, Australia, showed that daily sunscreen application to the head and arms could prevent nonmelanoma skin cancers and invasive melanomas.^{17,18} A case-control study in the United States showed that sunscreen use and sun avoidance were associated with a decreased risk for melanoma.¹⁹

Advise patients to use at least sun protective factor (SPF) 30 and broad-spectrum protection. New U.S. Food and Drug Administration labeling guidelines in 2011 make it easy to see these features on all bottles of sunscreen.²⁰ The AAD recommends using sunscreen to cover all exposed

skin whenever going outside, even on cloudy days. Sunscreen should be reapplied every 2 hours when outdoors and after being in the water.²¹

Skin Cancer Screening

The USPSTF found insufficient evidence (I statement) regarding the benefits and harms of having clinicians performing visual skin examinations to screen for skin cancer, particularly melanoma.²² A large German ecologic study found that a population-based screening initiative was associated with a 48% relative risk reduction in dying from melanoma after 10 years. However, only 19% of the eligible population underwent screening and the magnitude of benefit was about 1 melanoma death prevented for every 100,000 screened persons.²³ The USPSTF similarly found insufficient evidence regarding counseling adults about skin self-examination (I statement).¹⁶ The AAD responded to the I statement for clinician screening by noting that the USPSTF was not recommending against screening, just stating that evidence was inconclusive.²⁴ However, the USPSTF recommends that clinicians selectively offer counseling to adults older than 24 years with fair skin types about minimizing their exposure to UV radiation to reduce risk of skin cancer (C grade).¹⁶ The AAD encouraged persons at high risk for melanoma to ask a dermatologist how often to receive a clinical skin examination. The AAD further recommended that individuals perform regular skin self-examinations and see a dermatologist for any new or suspicious spots and spots that are changing, itching, or bleeding.²¹ The American Cancer Society (ACS) does not have a screening guideline for skin cancer but highlighted the importance of regular skin examinations for people at increased risk for skin cancer.²⁵ The ACS also noted that many clinicians perform routine skin examinations and encouraged patients to perform self-examinations.

Patients who have a clinical skin examination within the 3 years prior to a melanoma diagnosis have thinner melanomas than those who did not have a clinical skin examination.²⁶ Both new and changing nevi should be closely examined, as at least half of melanomas arise de novo from isolated melanocytes rather than pre-existing nevi. Also consider “opportunistic screening” as part of the complete physical examination for patients with significant sun exposure and patients over age 50 years without a previous skin examination or who live alone.

Detecting melanoma requires knowledge of how benign nevi change over time, often going from flat to raised or acquiring additional brown pigment. A web-based course has been shown to improve the skin cancer diagnostic and management skills of primary care clinicians.^{27,28}









Turn to Tables 10-4 through 10-6 on pp. 313–319 showing rough, pink, and brown nevi and their mimics.

Screening for Melanoma: The ABCDEs

Clinicians should apply the ABCDE method (Box 10-4) when screening moles for melanoma (this does not apply for nonmelanocytic lesions like seborrheic keratoses). The sensitivity of this tool for detecting melanoma ranges from 43% to 97%, and specificity ranges from 36% to 100%; diagnostic accuracy depends on how many criteria are used to define abnormality.²⁹ If two or more of these features are present, biopsy should be considered. The most sensitive is E, for evolution or change. Pay close attention to nevi that have changed rapidly based on objective evidence.

Review the ABCDE-EFG rule and photographs in Box 10-4. Also see Table 10-6, pp. 316–319, which provide additional helpful identifiers and comparisons of benign brown lesions with melanoma.

Box 10-4. The ABCDE Rule		
The ABCDE method has been used for many years to teach clinicians and patients about features suspicious for melanoma. ^{30–32} If two or more of these are present, risk of melanoma increases, and biopsy should be considered. Some have suggested adding EFG to help detect aggressive nodular melanomas. ³³		
<ul style="list-style-type: none">▪ Elevated▪ Firm to palpation▪ Growing progressively over several weeks		
	Melanoma	Benign Nevus
Asymmetry Of one side of mole compared to the other		
Border irregularity Especially if ragged, notched, or		

blurred		
Color variations More than two colors, especially blue-black, white (loss of pigment due to regression), or red (inflammatory reaction to abnormal cells)		
Diameter >6 mm Approximately the size of a pencil eraser		
Evolving Or changing rapidly in size, symptoms, or morphology		

With the exception of a homogenous blue color in a blue nevus, blue or black color within a larger pigmented lesion is especially concerning for melanoma.

Early melanomas may be <6 mm, and many benign lesions are >6 mm.

Evolution, or change, is the most sensitive of these criteria. A reliable history of change may prompt biopsy of a benign-appearing lesion.

Patient Screening: The Skin Self-Examination.

The AAD and the ACS recommend regular skin self-examination based on expert opinion.^{21,24} Instruct patients with risk factors for skin cancer and melanoma, especially those with a history of high sun exposure, prior or family history of melanoma, and ≥ 50 moles or >5 to 10 atypical moles, to perform regular skin self-examinations.

See Box 10-1, Patient Instructions for Skin Self-Examination, p. 297.

Approximately half of melanomas are initially detected by patients or their partners.

Table 10-1. Describing Primary Skin Lesions: Flat, Raised, and Fluid-Filled

Describe skin lesions accurately, including number, size, color, texture, shape, primary lesion, location, and configuration. *This table identifies common primary skin lesions and includes classic descriptions of each lesion with the diagnosis in italics.*

Flat Spots

If you run your finger over the lesion but do not feel the lesion, the lesion is *flat*. If a flat spot is small (<1 cm), it is a *macule*. If a flat spot is larger (>1 cm), it is a **patch**.

Macules (flat, small)



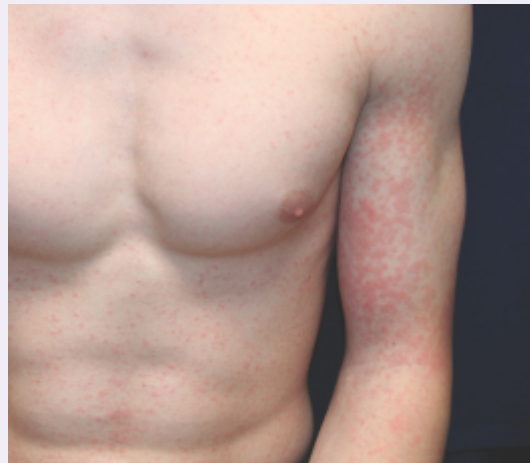

Multiple 3–8-mm erythematous confluent round macules on chest, back, and arms; *morbilliform drug eruption*



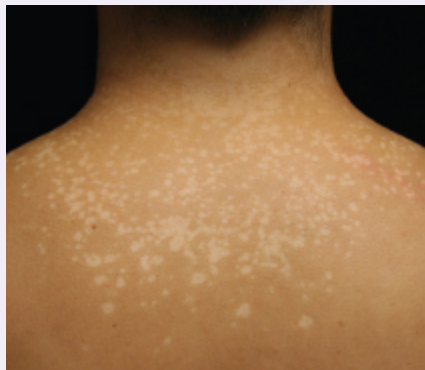

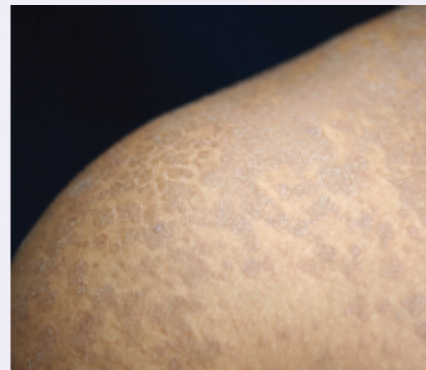

Multiple 2–5-mm hypopigmented, hyperpigmented, or tan round to oval macules on upper neck and back, upper chest, and arms with slight inducible scale on scraping (*tinea versicolor*)



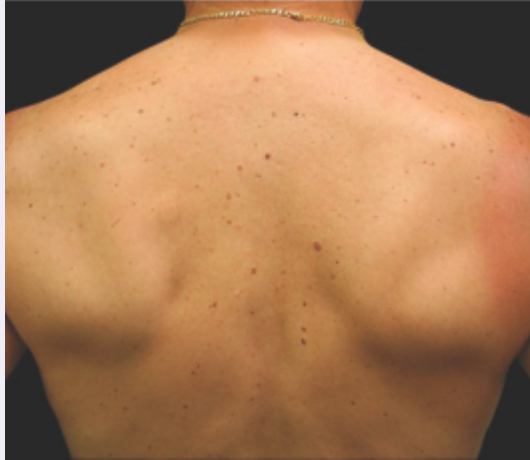

Multiple scattered 2–4-mm round and oval brown macules, symmetrically pigmented, on back and chest with reticular pattern on dermoscopy; *benign melanocytic nevi*



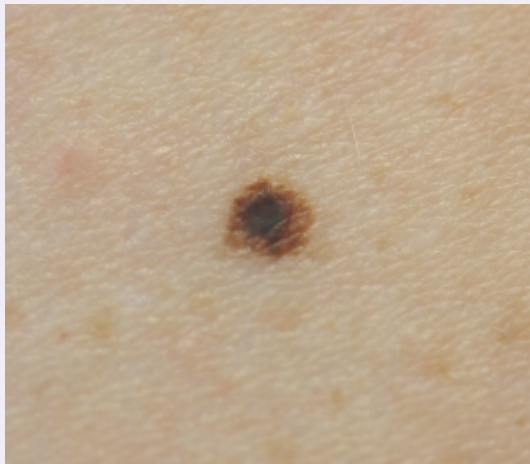

Solitary 6-mm dark brown round symmetric macule on upper back; *benign melanocytic nevus*



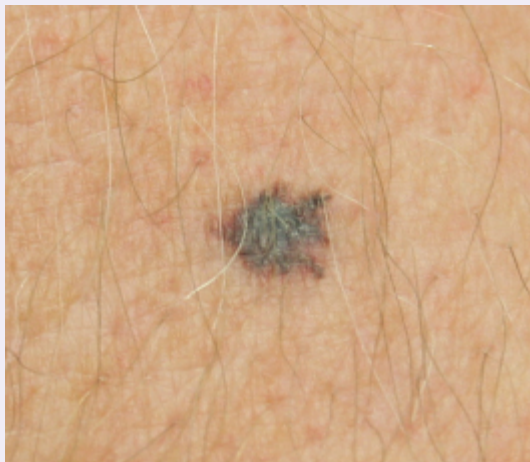

Solitary dark brown, blue-gray, and red 7-mm macule with irregular borders and fingerlike projections of pigment, on right forearm; *malignant melanoma*

Patches (flat, large)



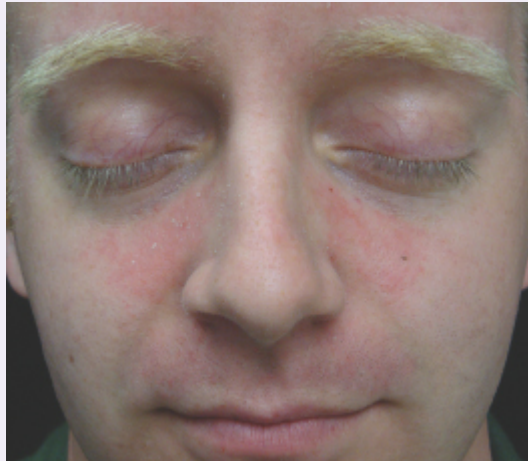

Bilaterally symmetric erythematous patches on central cheeks and eyebrows, some with overlying greasy scale; *seborrheic dermatitis*



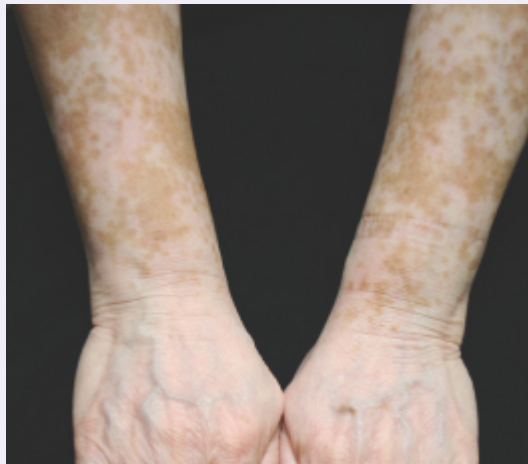

Large confluent completely depigmented patches on dorsal hands and distal forearms; *vitiligo*

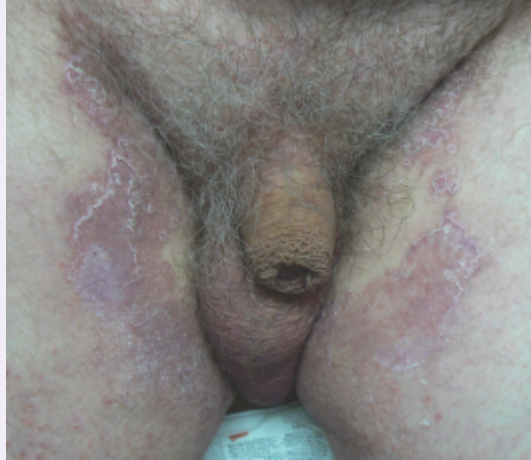

Bilateral erythematous, geographic patches with peripheral scaling, on inner thighs bilaterally, sparing the scrotum; *tinea cruris*

Raised Spots

If you run your finger over the lesion and it is palpable above the skin, it is *raised*. If a raised spot is small (<1 cm), it is a *papule*. If a raised spot is larger (>1 cm), it is a *plaque*.

Papules (raised, small)



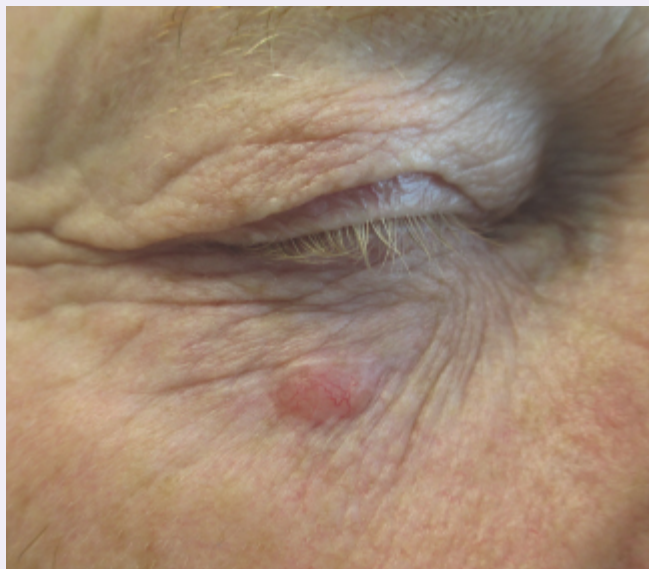

Solitary 7-mm oval pink pearly papule with overlying telangiectasias on right nasojugal fold; *basal cell carcinoma*



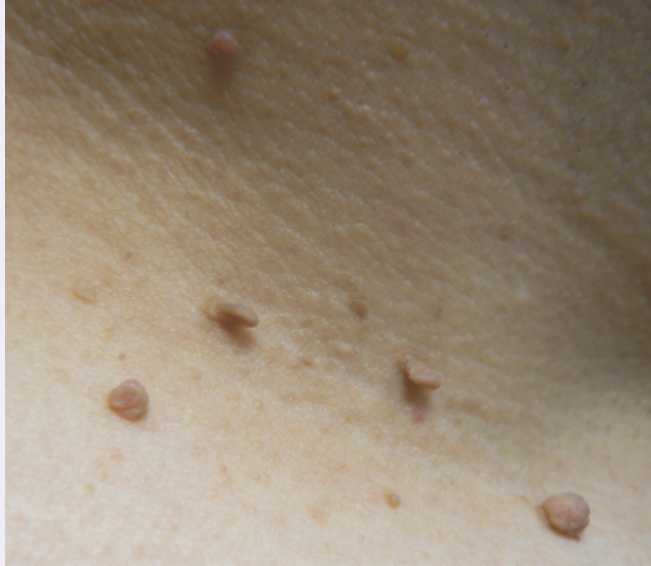

Multiple 2–4-mm soft, fleshy skin-colored to light brown papules on lateral neck and axillae in skin folds; *skin tags*



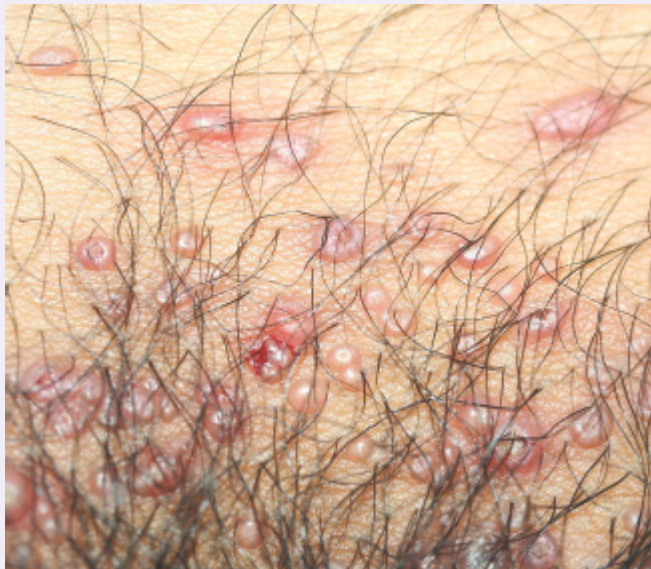

Multiple 3–5-mm pink firm smooth-domed papules with central umbilications, in mons pubis, and on penile shaft; *molluscum contagiosum*



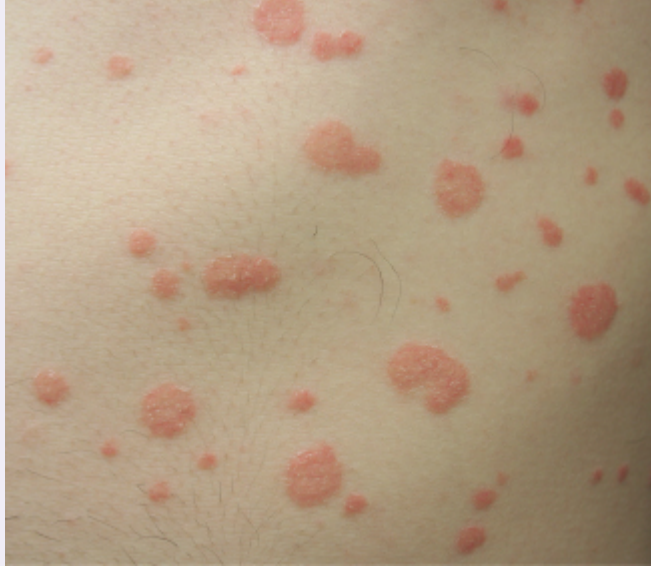

Scattered erythematous round drop-like, flat-topped well-circumscribed scaling papules and plaques on trunk; *guttate psoriasis*

Plaques (raised, large)



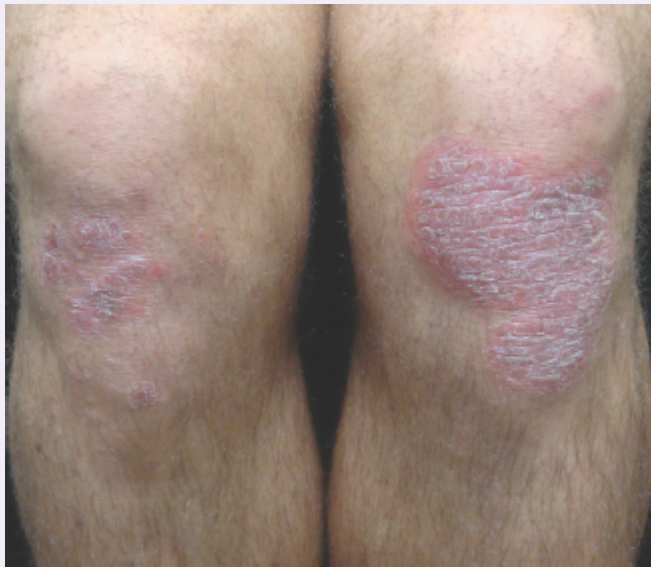

Scattered erythematous to bright pink well-circumscribed flat-topped plaques on extensor knees and elbows, with overlying silvery scale; *plaque psoriasis*



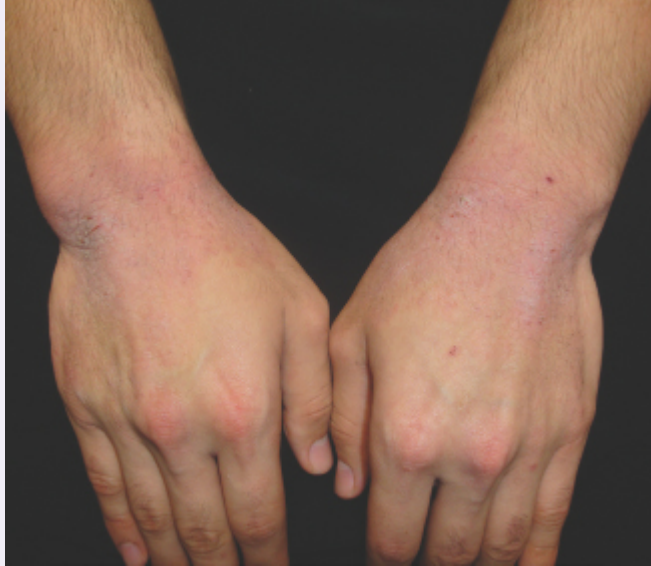

Bilateral erythematous, lichenified (thickened from rubbing) poorly circumscribed plaques on flexor wrists, antecubital fossae, and popliteal fossae; *atopic dermatitis*



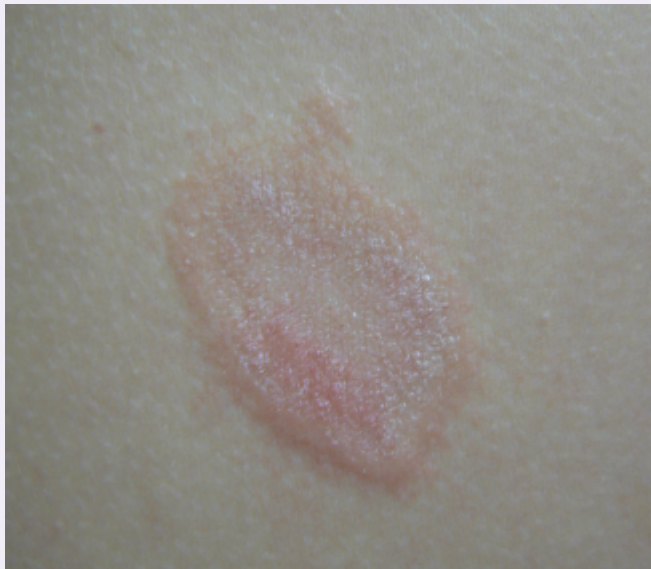

Single, oval, flat-topped superficial erythematous to skin-colored plaque on right abdomen; *herald patch of pityriasis rosea*



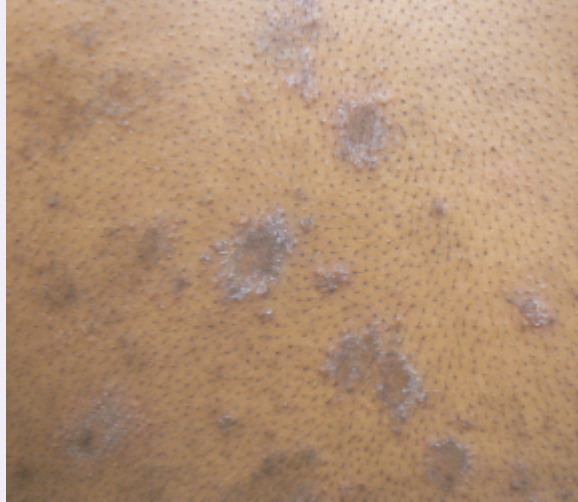

Multiple round to oval scaling violaceous plaques on abdomen and back; *pityriasis rosea*



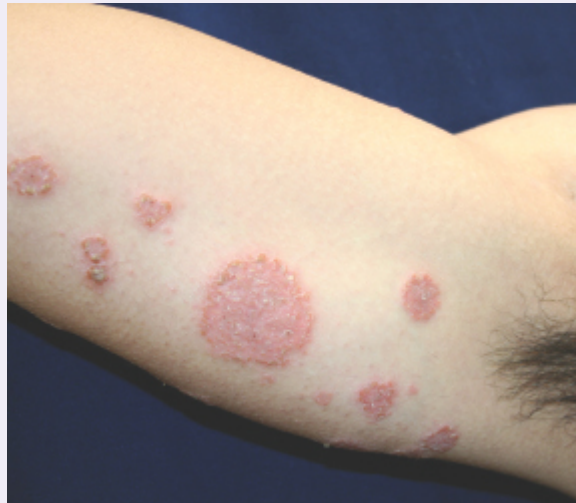

Multiple round coin-like eczematous plaques on arms, legs, and abdomen, with overlying dried transudate crust; *nummular dermatitis*

FLUID-FILLED LESIONS

If the lesion is raised, filled with fluid, and small (<1 cm), it is a *vesicle*. If a fluid-filled spot is larger (>1 cm), it is a *bulla*.

Vesicles (fluid-filled, small)



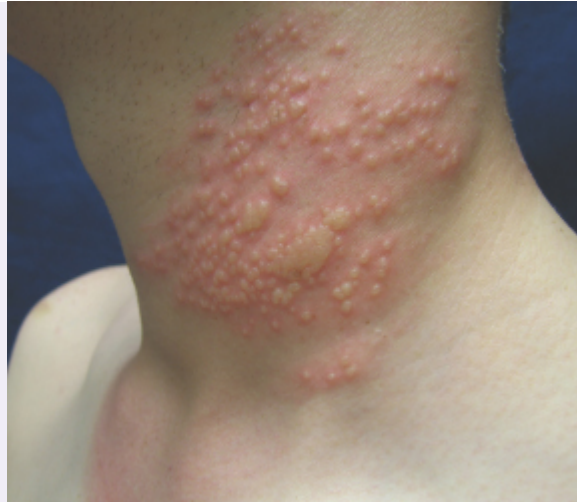

Multiple 2–4-mm vesicles and pustules on erythematous base, grouped together on left neck; *herpes simplex virus*



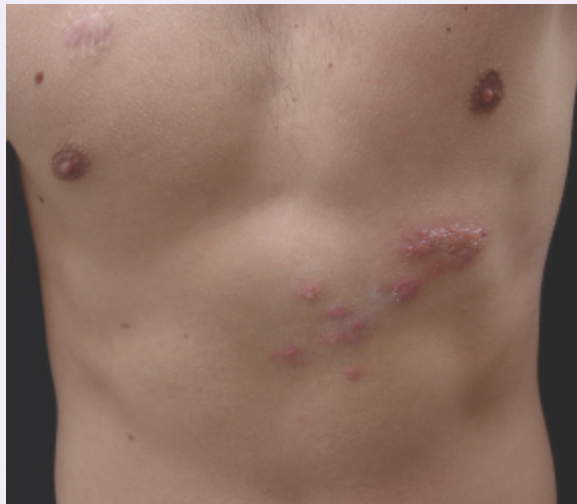

Grouped 2–5-mm vesicles on erythematous base on left upper abdomen and trunk in a dermatomal distribution that does not cross the midline; *herpes zoster*, or shingles



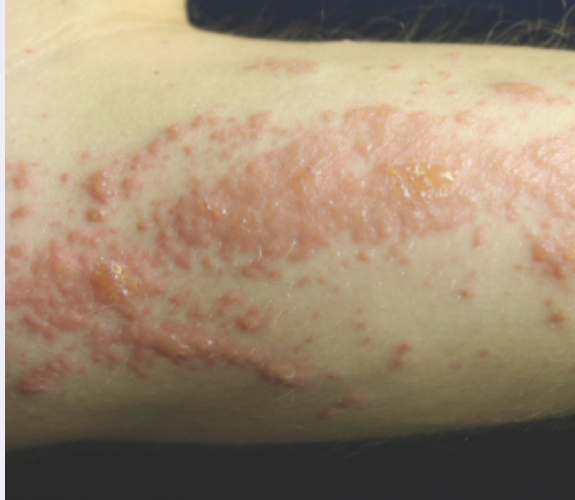

Scattered 2–5-mm erythematous papules and vesicles with transudate crust, some with linear arrays, on forearms, neck, and abdomen; *rhus dermatitis* or *allergic contact dermatitis* from poison ivy

Bullae (fluid-filled, large)



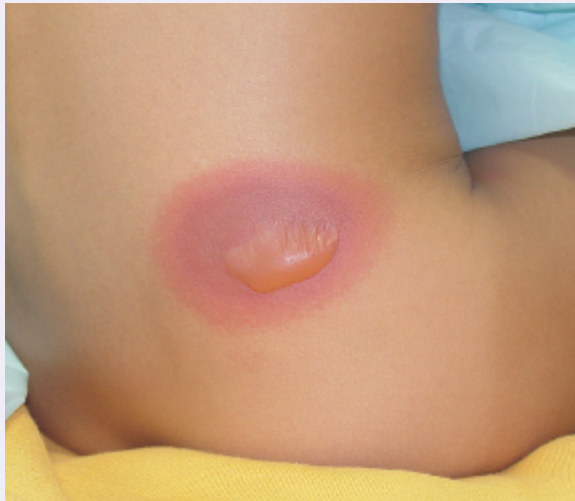

Solitary 8-cm dusky oval patch with smaller inner violaceous patch and central 3.5-cm tense bulla, on right posterior lower back; *bullous fixed drug eruption*



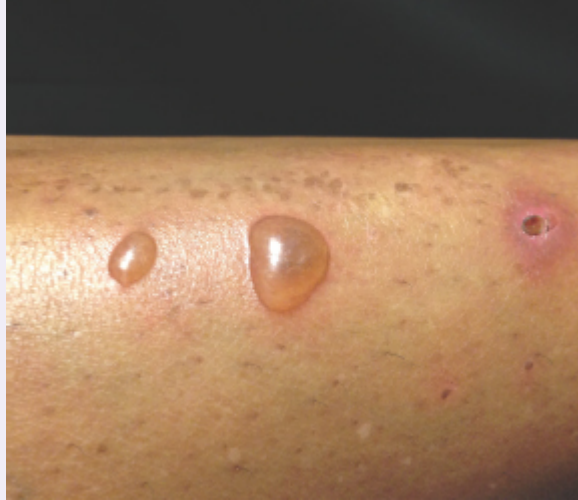

Several tense bullae on lower legs; *insect bites*



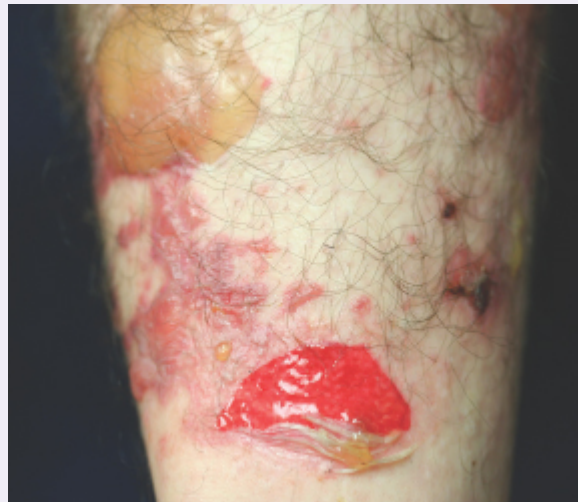

Many vesicles and tense bullae up to 4 cm, some having unroofed and left large (4-cm) erosions, on lower legs bilaterally up to the line of the top of combat boots; *an inherited skin fragility disorder*

Table 10-2. Additional Primary Lesions: Pustules, Furuncles, Nodules, Cysts, Wheals, Burrows

Pustule: Small palpable collection of neutrophils or keratin that appears white



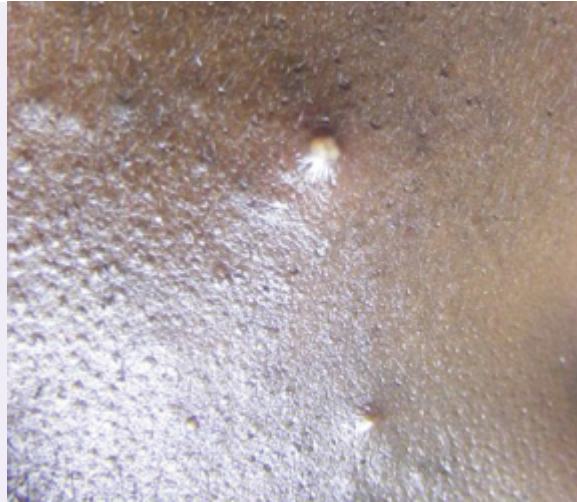

~15–20 pustules and acneiform papules on buccal



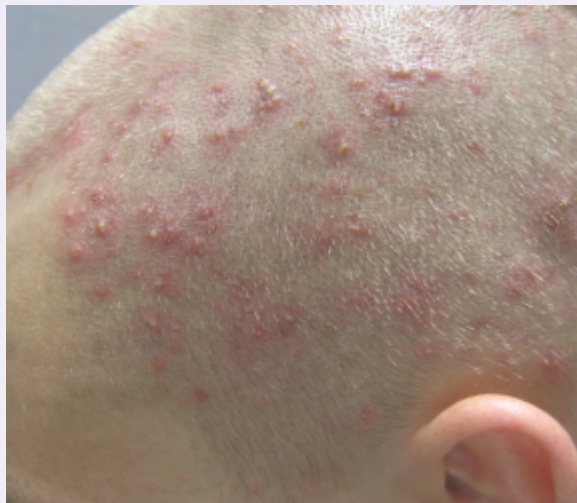

~30 2–5-mm erythematous papules and pustules on frontal, temporal, and parietal scalp; *acne vulgaris* pustules on frontal, temporal, and parietal scalp; *bacterial folliculitis*

Furuncle: Inflamed hair follicle; multiple furuncles together form a *carbuncle*



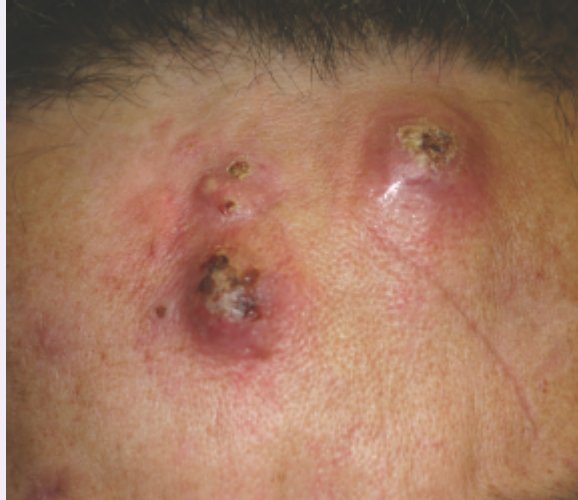

Two large (2-cm) furuncles on forehead, without fluctuance; *furunculosis* (Note: fluctuant deep infections are *abscesses*)

Nodule: Larger and deeper than a papule



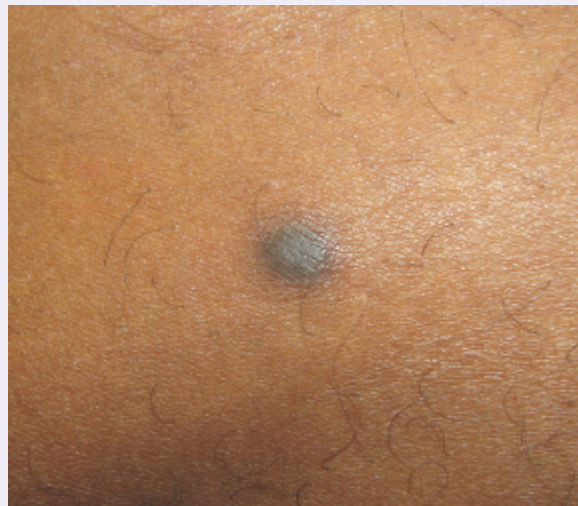

Solitary blue-brown 1.2-cm firm nodule with positive dimple sign and hyperpigmented rim on left lateral thigh; *dermatofibroma*

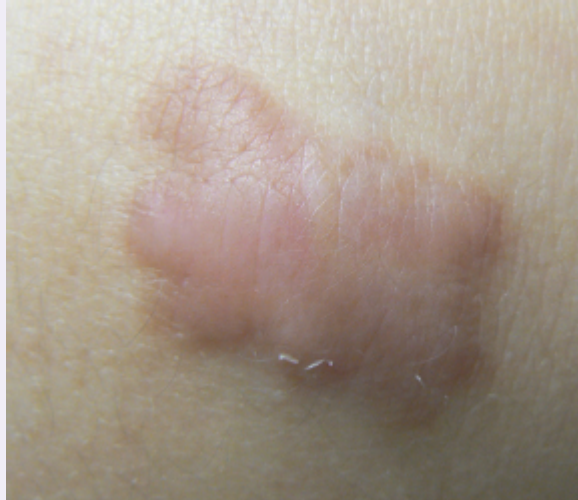

Solitary 4-cm pink and brown scar-like nodule on central chest at site of previous trauma; *keloid*

Subcutaneous Mass/Cyst: Whether mobile or fixed, cysts are encapsulated collections of fluid or semisolid



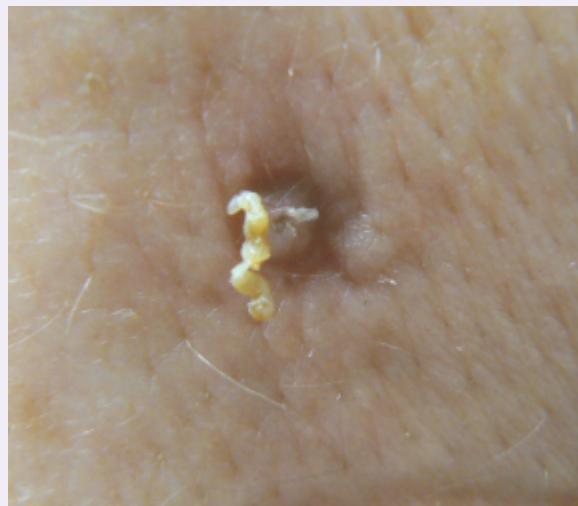

Solitary 2-cm tethered subcutaneous cyst with overlying punctum releasing caseous whitish yellow substance with foul odor; *epidermal inclusion cyst*



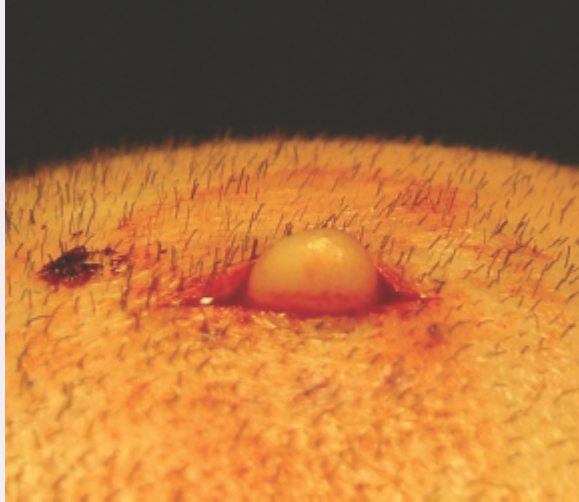

Three 6–8-mm mobile subcutaneous cysts on vertex scalp, that on excision reveal pearly white balls; *pilar cysts*



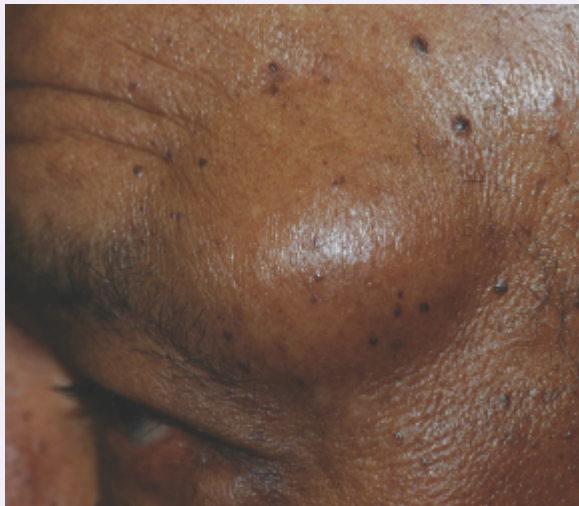

Solitary 9-cm mobile rubbery subcutaneous mass on left temple; *lipoma*

Wheal: Area of localized dermal edema that evanesces (comes and goes) within a period of 1–2 days; this is the essential primary lesion of *urticaria*



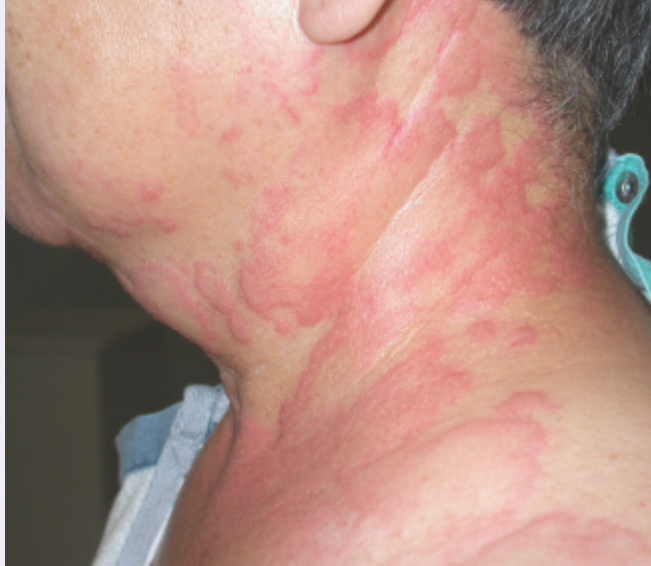

Many variably sized (1–10-cm) wheals on lateral neck, shoulders, abdomen, arms, and legs; *urticaria*

Burrow: Small linear or serpiginous pathways in the epidermis created by the scabies mite



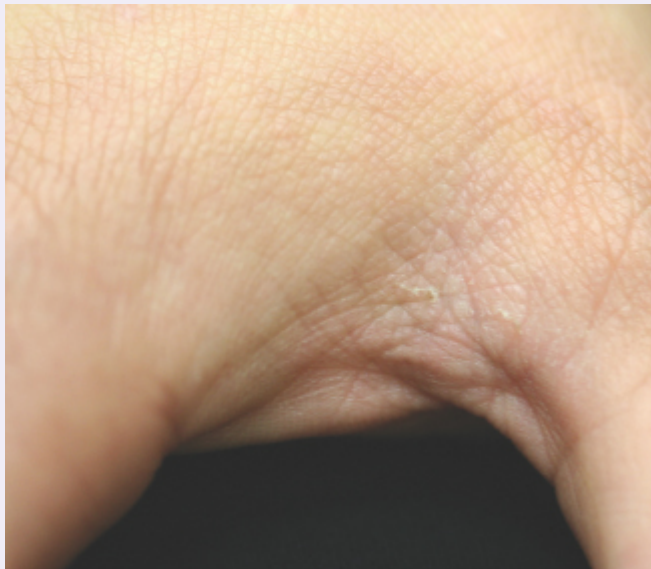

Multiple small (3–6-mm) erythematous papules on abdomen, buttocks, scrotum, and shaft and head of penis, with four *burrows* noted on interdigital web spaces; *scabies*

Table 10-3. Dermatology Safari: Benign Lesions

Practice makes perfect . . . Look for these common lesions during your clinical rotations. Perform a skin examination on as many patients as you can. If you are unsure about identifying the lesion, ask your instructors or supervising clinicians for help.

Cherry Angiomas



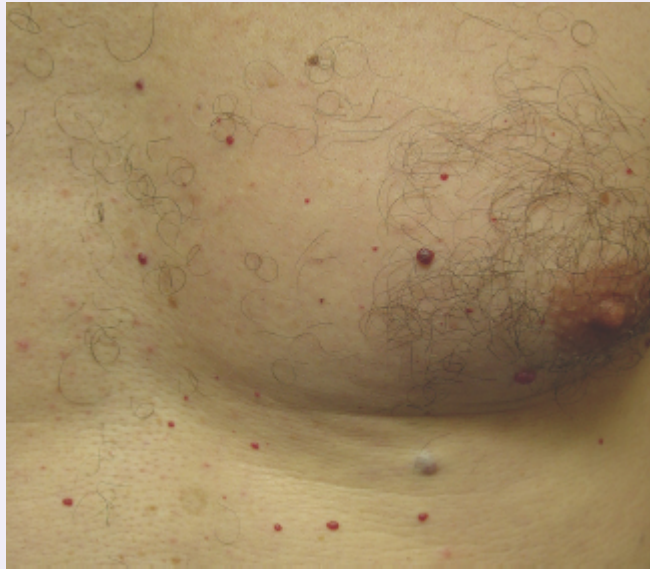

Seborrheic Keratosis



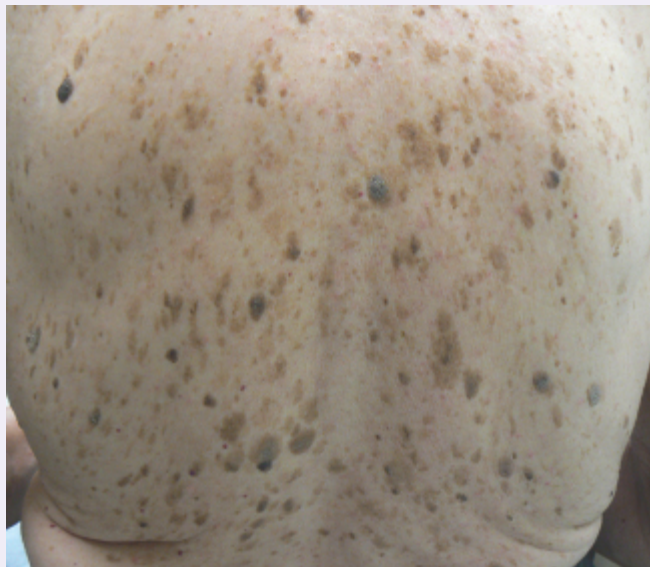

Solar Lentigines



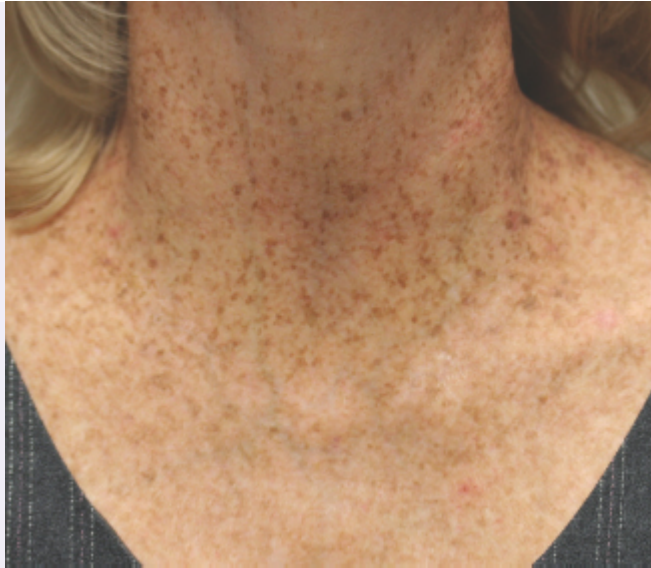

Benign Melanocytic Nevi



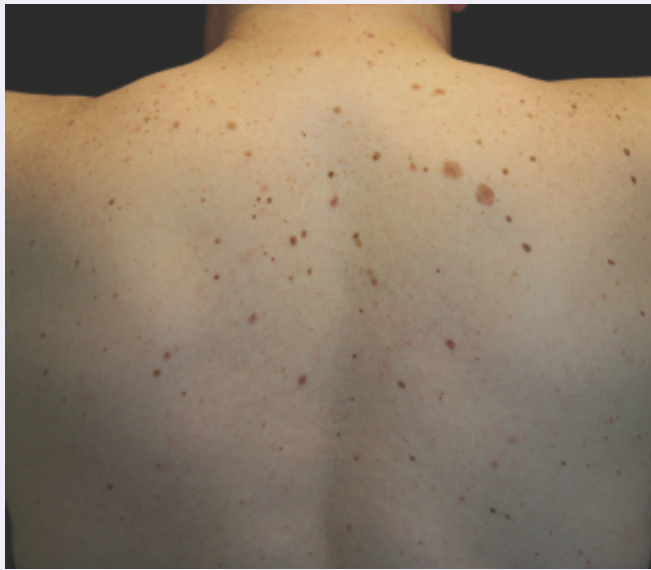

Dermatofibroma



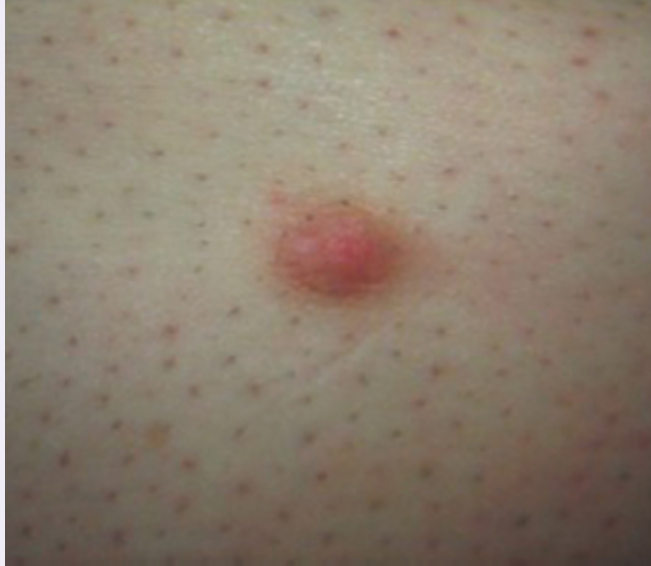

Keloids



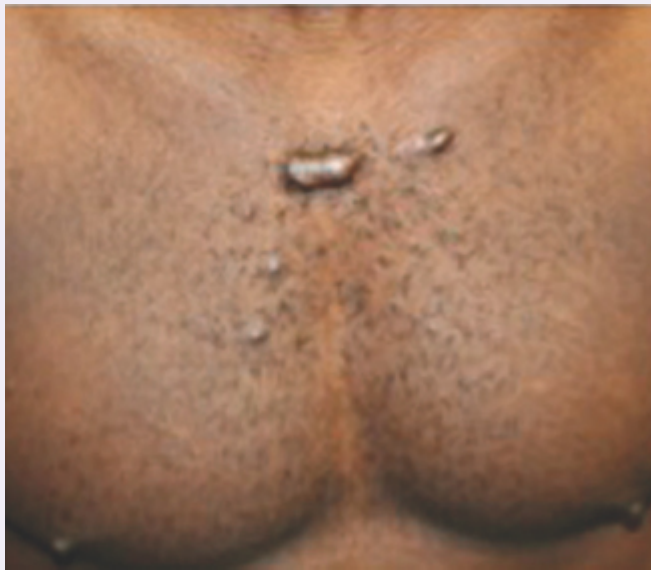

Epidermal Inclusion Cyst



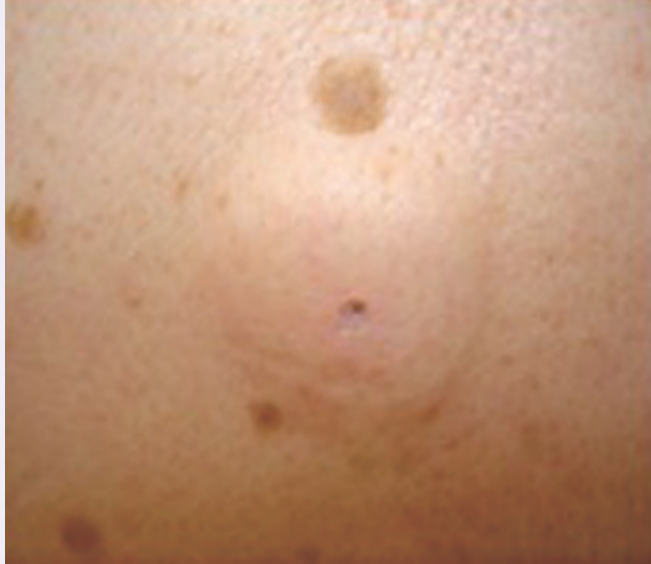

Pilar Cyst



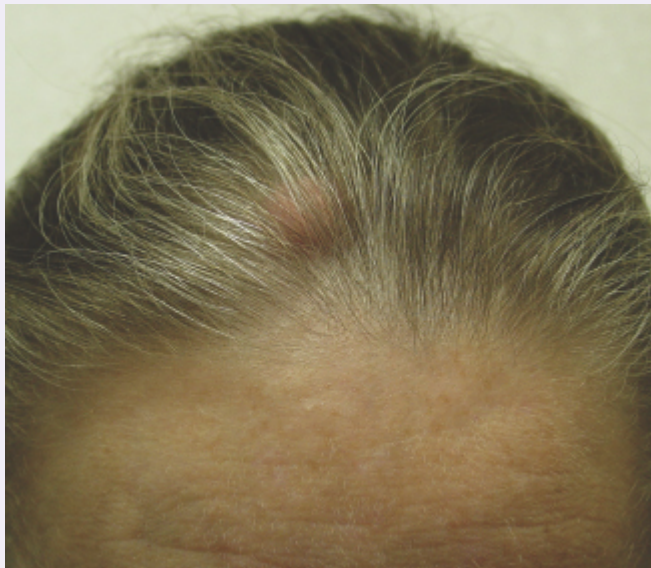

Lipoma



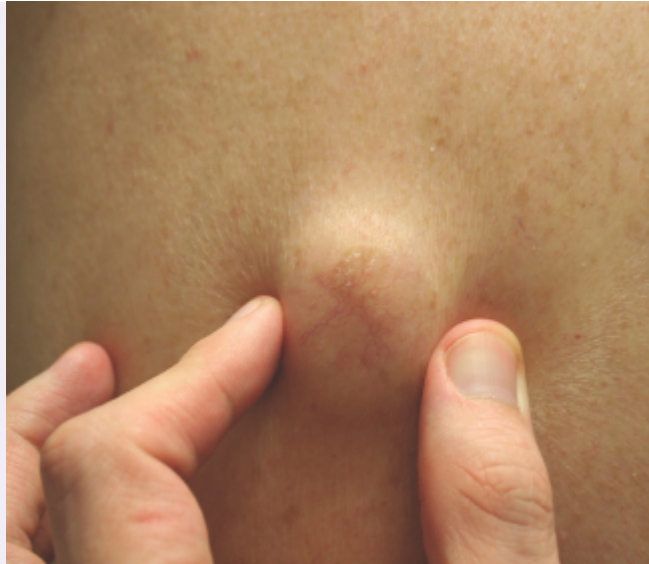

Table 10-4. Rough Lesions: Actinic Keratoses, Squamous Cell Carcinoma, and Their Mimics

Patients commonly report feeling rough lesions. Many are benign, like seborrheic keratoses or warts, but squamous cell carcinoma (SCC) and its precursor actinic keratosis can also feel rough or keratotic. SCC most commonly arises on sun-damaged skin of the head, neck, and dorsal arms and hands and can metastasize if left untreated. It consists of more mature cells usually resembling the spinous layer of the epidermis and accounts for ~16% of skin cancers. If left untreated, *actinic keratoses* progress to SCC at a rate of about 1 in 1,000 per year. Counsel affected patients about sun avoidance and use of sunscreen and offer treatment to prevent progression to SCC.

ACTINIC KERATOSIS AND SQUAMOUS MIMICS CELL CARCINOMA

Actinic Keratosis

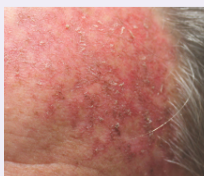

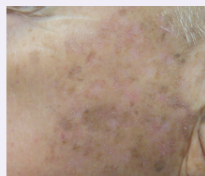

Superficial Xerosis or Seborrheic Dermatitis



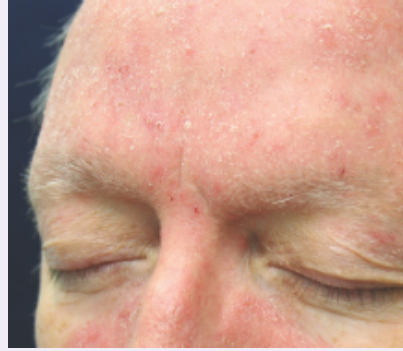

- Actinic keratosis after field therapy with 5-fluorouracil (left photo)
- Often easier to feel than to see
- Superficial keratotic papules “come and go” on sun-damaged skin
- May occur in same distribution on forehead, central face
- Scale is less keratotic and will improve with moisturizers, mild topical steroids

Cutaneous Horn/Keratotic Scale



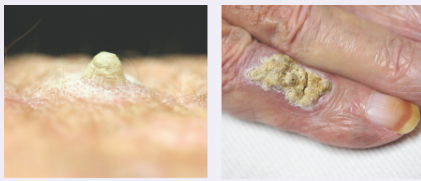

- The prototypic keratotic scale of actinic keratoses and SCC is formed by keratin and can result in a cutaneous horn
- Cutaneous horns should generally be biopsied to rule out SCC

Warts



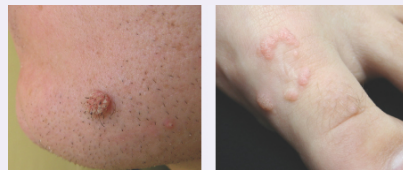

- Usually skin-colored to pink, texture more verrucous than keratotic
- May be filiform
- Often have hemorrhagic punctae that can be seen with a magnifying glass or dermatoscope

Squamous Cell Carcinoma



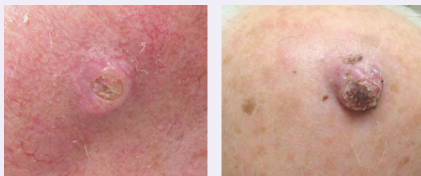

- Keratoacanthomas are SCCs that arise rapidly and have a crateriform center
- Often have a smooth but firm border
- SCCs can become quite large if left untreated (Note: highest sites of metastasis are the scalp, lips, and ears)

Seborrheic Keratosis



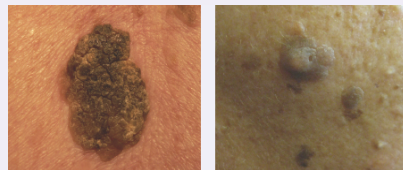

- Often have a verrucous texture
- Appear like a “stuck-on” or flattened ball of wax
- May crumble or bleed if picked
- Specific features on dermoscopy such as milium-like cysts or comedone-like openings are reassuring, if present

- May be erythematous, if inflamed

Table 10-5. Pink Lesions: Basal Cell Carcinoma and Its Mimics

Basal cell carcinoma (BCC) is the most common cancer in the world. Fortunately, it rarely spreads to other parts of the body. Nonetheless, it can invade and destroy local tissues, causing significant morbidity to the eye, nose, or brain. BCC consists of immature cells similar to those in the basal layer of the epidermis, and accounts for roughly 80% of all skin cancers. BCCs should be biopsied for confirmation before treatment. Review the BCC features below and how they contrast with mimics that are benign.

BASAL CELL CARCINOMAS

MIMICS

Superficial Basal Cell Carcinoma



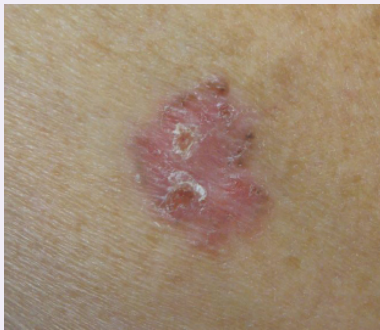

- Pink patch that does not heal
- May have focal scaling

Actinic Keratosis and Squamous Cell Carcinoma In Situ



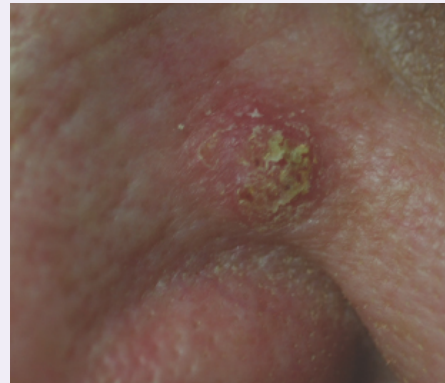

- Actinic keratosis or squamous cell carcinoma in situ usually has keratotic scaling

Nodular Basal Cell Carcinoma

Sebacaceous Hyperplasia



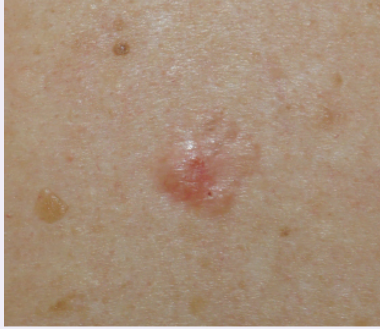

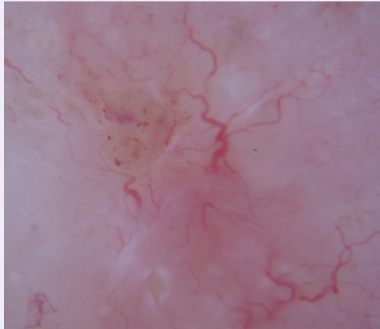

- Pink papule (top), often with translucent or pearly appearance and overlying telangiectasias
- May have focal pigmentation
- Dermoscopy (bottom) shows arborizing vessels, focal pigment globules, and other specific patterns



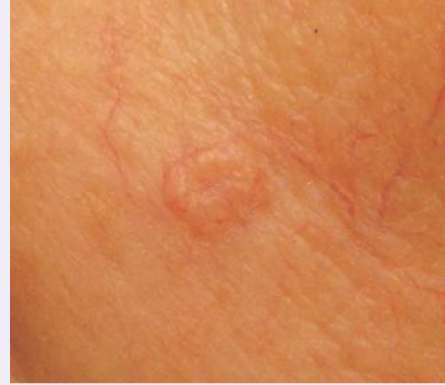

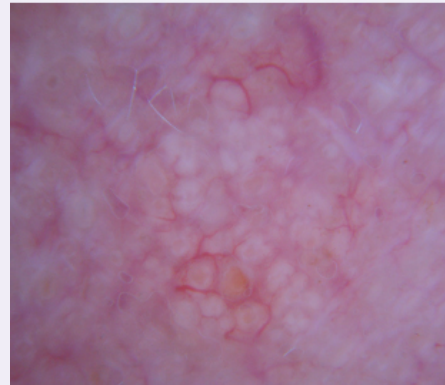

- Yellowish globular papules, often with central depression, on forehead and cheeks (top)
- Dermoscopy (bottom) shows telangiectasias that go around sebaceous glands rather than over them as in BCC

Fibrous Papule



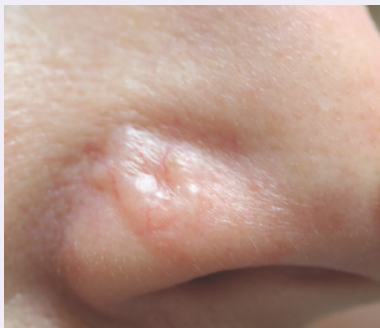

- 1-cm pearly pink plaque with central depression and overlying arborizing telangiectasias on nasal ala

Ulcerated Basal Cell Carcinoma



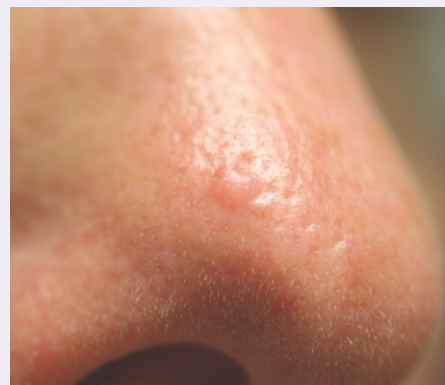

- Skin-colored to pink papule on the nose, without telangiectasias
- May become excoriated

Squamous Cell Carcinoma



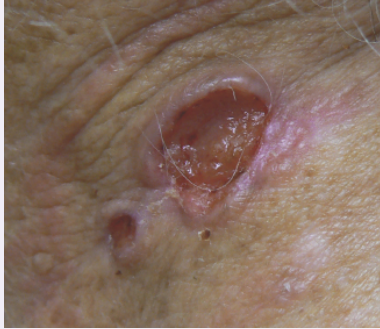

- Nonhealing ulcer, resulting in “*rolled border*”



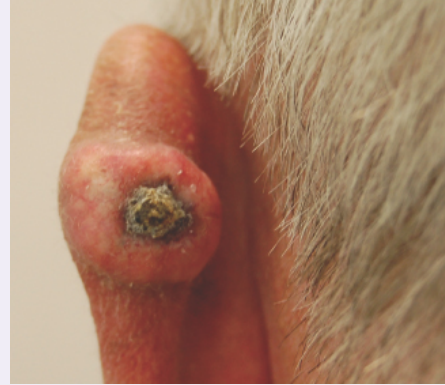

- May also be ulcerated
- Firmer at edges than BCC

Table 10-6. Brown Lesions: Melanoma and Its Mimics

Most patients have brown spots on their body surface if you look thoroughly. Although these are usually freckles, benign nevi, solar lentigines, or seborrheic keratoses, you and the patient must look closely for any that stand out as a possible melanoma. The best way to detect a melanoma is to do numerous skin examinations so that you recognize brown lesions that are benign. With enough practice, when you see a melanoma, it will stick out as the “ugly duckling.” Review the ABCDE rule and photographs on pp. 303–304, which provide additional helpful identifiers and comparisons.

MELANOMAS

Amelanotic Melanoma

MIMICS

Skin Tags or Intradermal Nevus



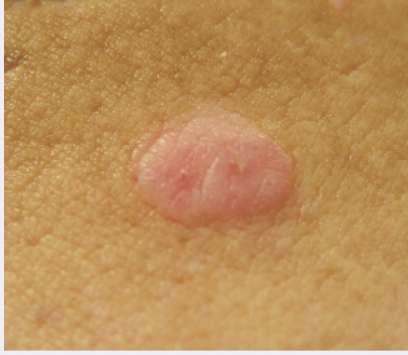

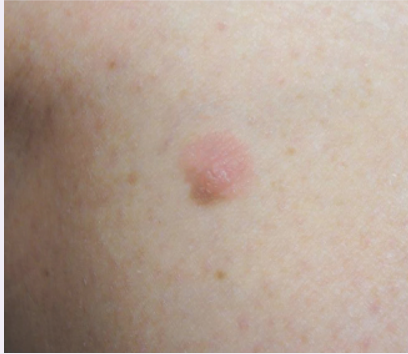

- Usually in very fair-skinned people
- *Evolution or rapid change* is the most important feature, because variegation or dark pigment is missing in this type



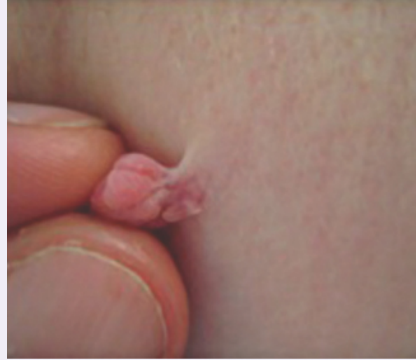

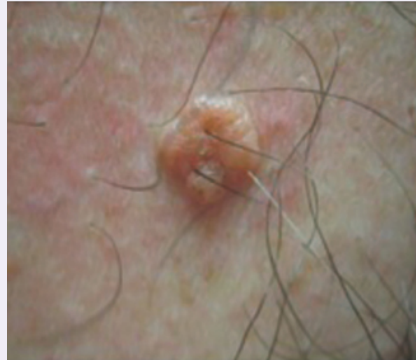

- Soft and fleshy
- Often around neck, axillae, or back
- Sessile nevi may have a hint of brown pigmentation

Melanoma *In Situ*



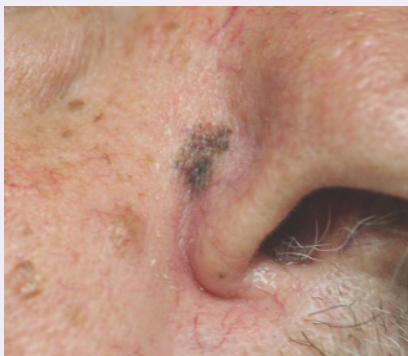

- On sun-exposed or sun-protected skin
- Look for ABCDE features

Melanoma

Solar Lentigo



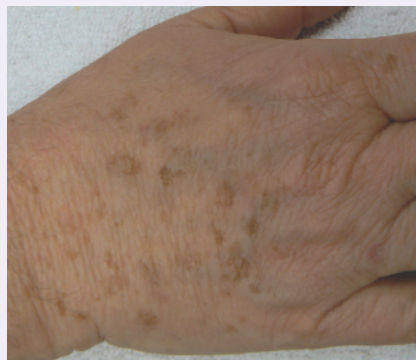

- On sun-exposed skin
- Light brown and uniform in color but may be asymmetric

Dysplastic Nevus



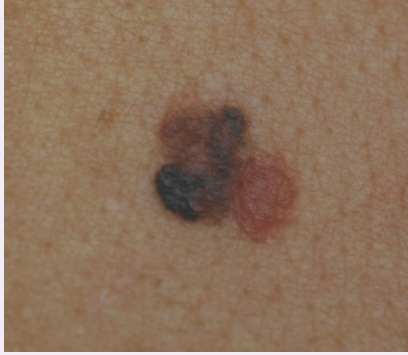

- May arise de novo or in existing nevi and exhibits ABCDEs
- Patients with many dysplastic nevi have increased risk of melanoma

Melanoma



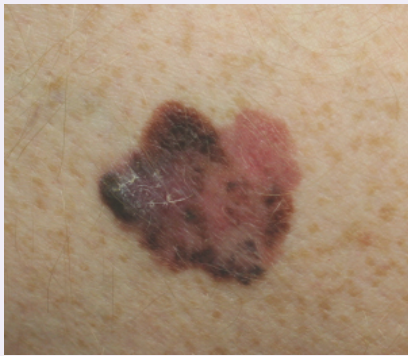

- May have *variegated color* (browns, red)
- Has melanocytic features on dermoscopy

Melanoma



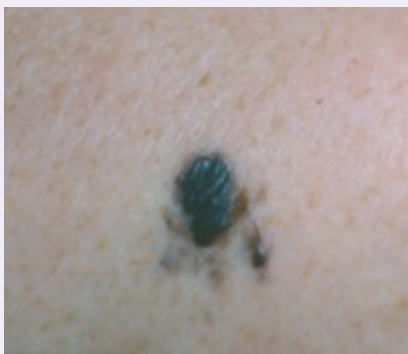

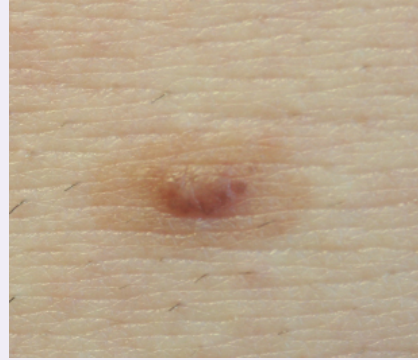

- May have macular base and papular central “fried egg” component
- Compare to the patient’s other nevi and monitor changes

Inflamed Seborrheic Keratosis



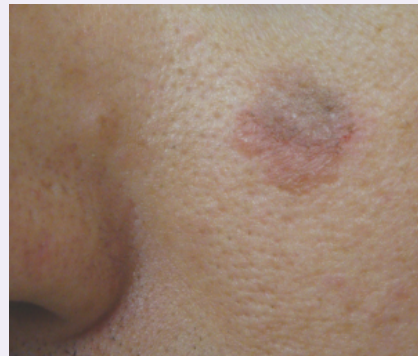

- Can sometimes mimic a melanoma if it has an erythematous base
- Dermoscopy helps the trained eye distinguish these

Seborrheic Keratosis



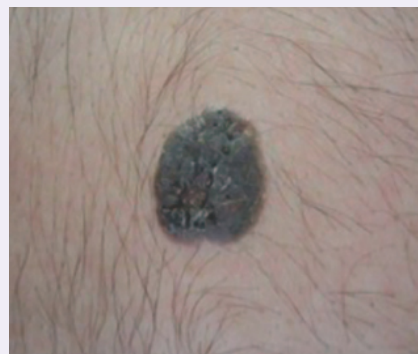

- May be uniform in color but *asymmetric*; key feature is *rapid change or evolution*

Acral Melanoma



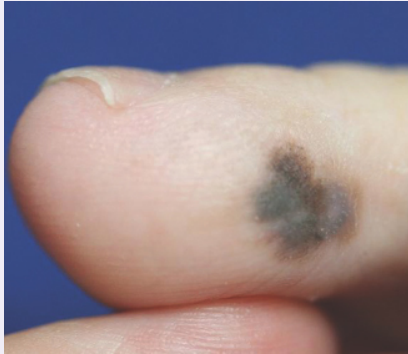

- Rapid change or evolution helps detect acral melanoma
- Consider biopsies if >7 mm, rapidly growing, or concerning features on dermoscopy

Melanoma with Blue-Black Areas



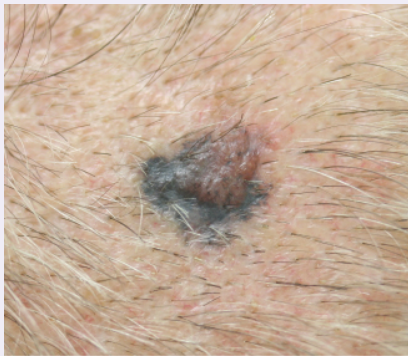

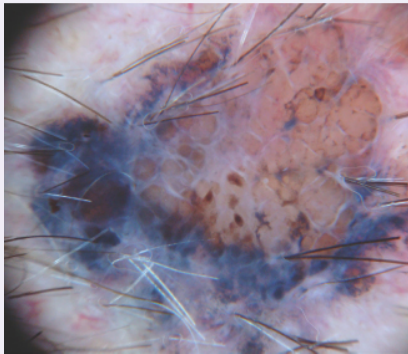

- Blue-black areas are concerning for melanoma, especially if they are

- Stuck-on and verrucous, may be darkly pigmented

Acral Nevus



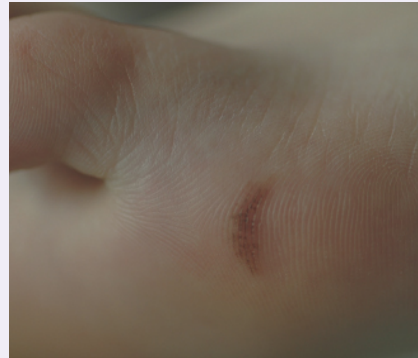

- Likely benign if <7 mm and has a reassurance pattern on dermoscopy, such as the parallel furrow or lattice patterns

Blue Nevus



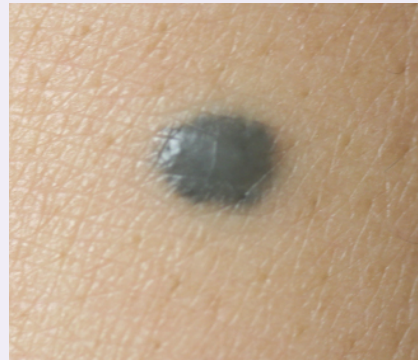

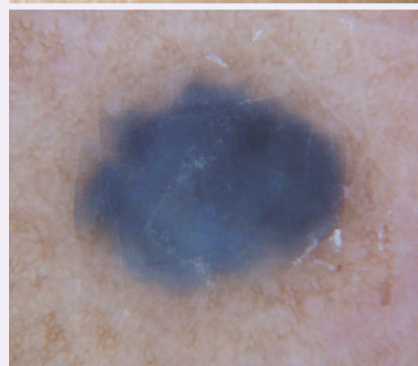

- Blue nevi have a homogenous blue-gray appearance, clinically and on

asymmetric

dermoscopy



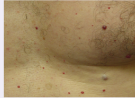
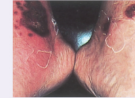
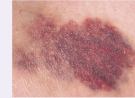
Finding the Ugly Duckling: As you evaluate changing brown lesions in the context of the patient's other nevi and lentigines, the "ugly duckling" is the nevus that looks different from the patient's other nevi. A patient may have many atypical nevi with surrounding macular components and central papular components, but they all look the same. Find the patient's *signature nevus*, then search for the ugly duckling that looks different from the patient's typical "signature" nevi.

Most dermatologists now rely on a dermoscope to evaluate pigmented lesions, which allows them to detect melanomas when they are thinner. With training, dermoscopy can help distinguish nevi with reassuring patterns from possible early melanomas. Even without dermoscopy, however, a keen eye actively inspecting the skin for "ugly ducklings" is likely to detect melanomas when they arise.



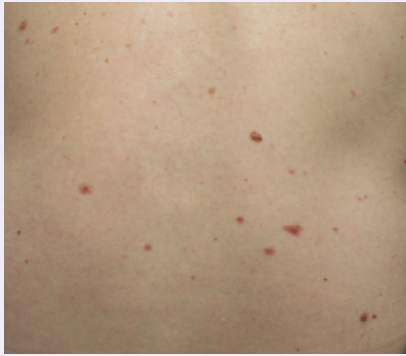

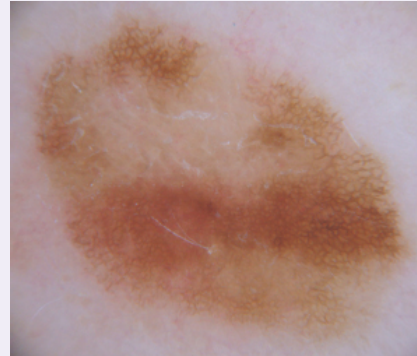

This patient has multiple atypical nevi on his back (left), but the one on his back just to the right of midline (enlarged right image) stands out as the "ugly duckling" because it has three colors; the white area showed melanoma in situ on biopsy.

Table 10-7. Vascular and Purpuric Lesions of the Skin

	VASCULAR LESIONS			PURPURIC LESIONS	
	Spider Angioma ^a	Spider Vein ^a	Cherry Angioma	Petechia/Purpura	Ecchymosis
					
Color and Size	Fiery red; from very small to 2 cm	Bluish; size variable, from very small to several inches	Bright or ruby red; may become purplish with age; 1–3 mm	Deep red or reddish purple, fading away over time; petechia, 1–3 mm; purpura are larger	Purple or purplish blue, fading to green, yellow, and brown with time; variable size, larger than petechiae, >3 mm
Shape	Central body, sometimes raised, surrounded by erythema and radiating legs	Variable; may resemble a spider or be linear, irregular, cascading	Round, flat, or sometimes raised; may be surrounded by a pale halo	Rounded, sometimes irregular; flat	Rounded, oval, or irregular; may have a central subcutaneous flat nodule (a hematoma)
Pulsatility and Effect of Pressure	Often seen in center of the spider when pressure with a glass slide is applied; pressure on the body causes blanching of the spider	Absent; pressure over the center does not cause blanching, but diffuse pressure blanches the veins	Absent; may show partial blanching, especially if pressure applied with edge of a pinpoint	Absent; no effect from pressure	Absent; no effect from pressure
Distribution	Face, neck, arms, and upper trunk; almost never below the waist	Most often on the legs, near veins; also on the anterior chest	Trunk; also extremities	Variable Blood outside the vessels; may suggest a bleeding disorder or, if petechiae, emboli to skin; palpable purpura in <i>vasculitis</i>	Variable Blood outside the vessels; often secondary to bruising or trauma; also seen in bleeding disorders
Significance	Single spider angiomas are normal and are common on the face and chest; also seen in pregnancy and liver disease	Often accompanies increased pressure in the superficial veins, as in varicose veins	None; increases in size and numbers with aging		

^aThese are telangiectasias, or dilated small vessels that look red or bluish.
Sources of photos: Spider Angioma—Marks R. *Skin Disease in Old Age*. JB Lippincott; 1987 and Petechia/Purpura—Kelley WN. *Textbook of Internal Medicine*. JB Lippincott; 1989.

Table 10-8. Hair Loss⁶

When taking a complete history of hair loss, include the duration, acuity of onset, cause from decreased hair density or increased shedding, the pattern (diffuse or localized), medication history, hair care practices, and associated medical conditions or stressors. *Decrease in hair density* is usually caused by male or female pattern hair loss, but less commonly by scarring alopecias. *Hair shedding from the roots* is often caused by *telogen effluvium*, *alopecia areata*, *anagen effluvium* (insults to the hair shaft from exposure to agents like chemotherapy) or less commonly, scarring alopecias. Perform a hair pull test to look for the percentage of telogen hairs. *Hair shedding from breakage at the hair shaft* is often caused by *tinea capitis*, improper hair care, and less commonly hair shaft disorders or *anagen effluvium*. Perform a tug test to look for hair fragility. See Figures 10-27 and 10-28 on p. 295 for examples of the hair pull test and tug test.

GENERALIZED OR DIFFUSE HAIR LOSS

Male and female pattern hair loss affects over half of men by their 50 years of age, and over half of women by their 80 years of age. In men, look for frontal hairline regression and thinning on the posterior vertex; in women, look for thinning that spreads from the crown down without hairline regression. Severity is described by standardized classifications: Norwood–Hamilton (men) and Ludwig (women). The *hair pull test* is normal or only pulls a few hairs.



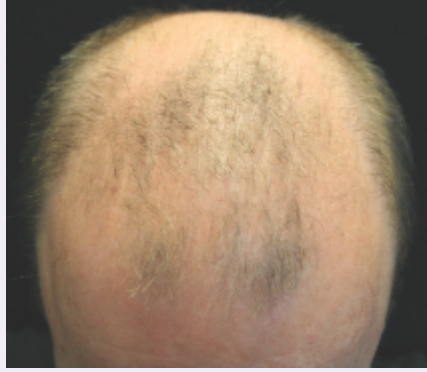

Male pattern hair loss (MPHL)



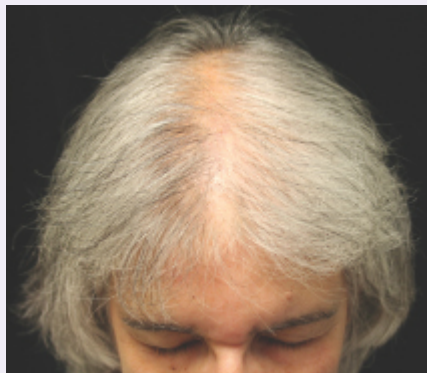

Female pattern hair loss (FPHL)

Telogen Effluvium and Anagen Effluvium

In *telogen effluvium*, overall, the patient's scalp and hair distribution appear normal, but a positive *hair pull test* reveals most hairs have telogen bulbs. In *anagen effluvium*, there is diffuse hair loss from the roots. The *hair pull test* shows few if any hairs with telogen bulbs.



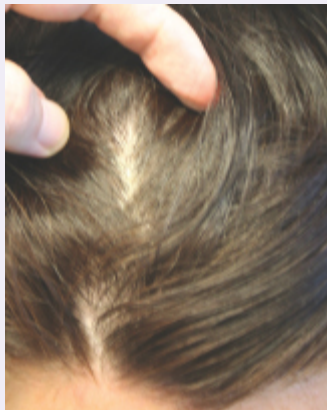

Normal hair part width in telogen effluvium



Positive hair pull test in telogen effluvium showing all hairs have telogen bulbs



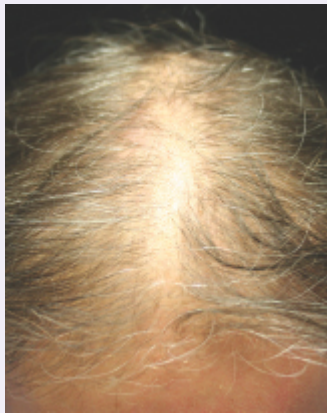

Anagen effluvium

FOCAL HAIR LOSS

Alopecia Areata

There is sudden onset of clearly demarcated, usually localized, round or oval patches of hair loss leaving smooth skin without hairs, in children and young adults. There is no visible scaling or erythema.





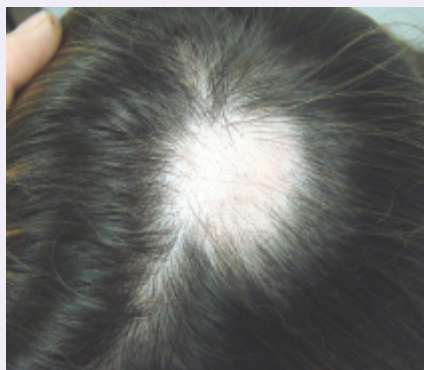

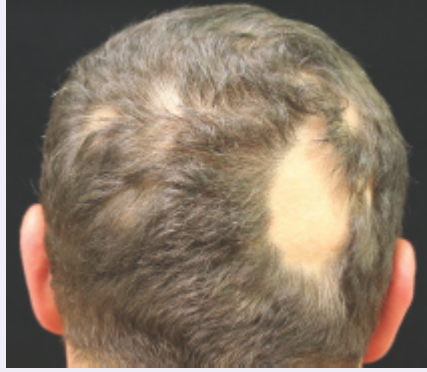

Tinea Capitis ("Ringworm")

There are round scaling patches of alopecia, mostly seen in children. There may be "black dots" of broken hairs and comma or corkscrew hairs on dermoscopy. Usually caused by *Trichophyton tonsurans* from humans, and less commonly, *Microsporum canis* from dogs or cats. Boggy plaques are called kerions.



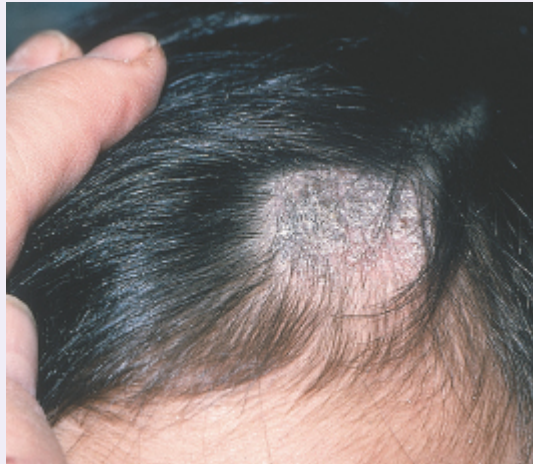

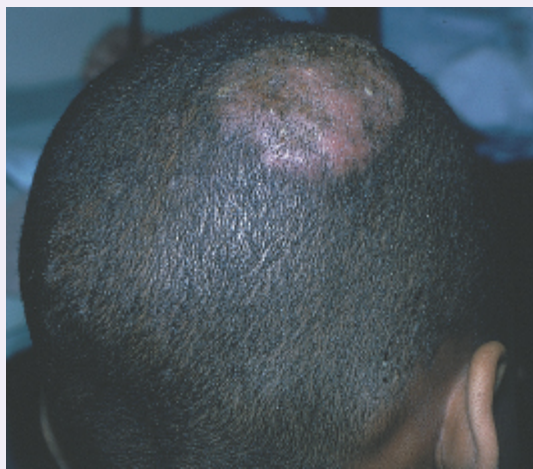

Scarring Alopecia

Scarring on the scalp is characterized by shiny skin, complete loss of hair follicles, and often, discoloration. Presence of any scarring should prompt referral to a dermatologist for possible scalp biopsy if the patient desires treatment. Examples of scarring alopecia include central centrifugal scarring alopecia and discoid lupus erythematosus, among others.



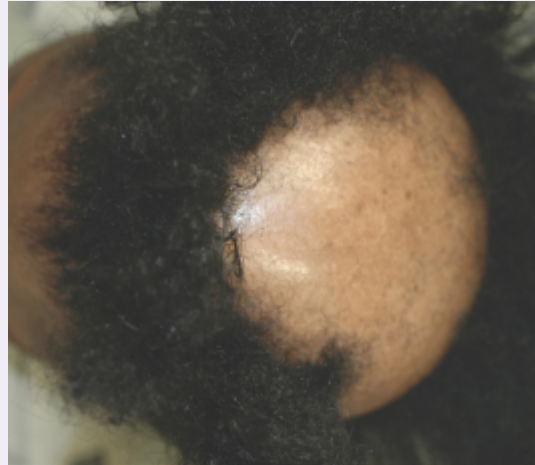

Central centrifugal scarring alopecia



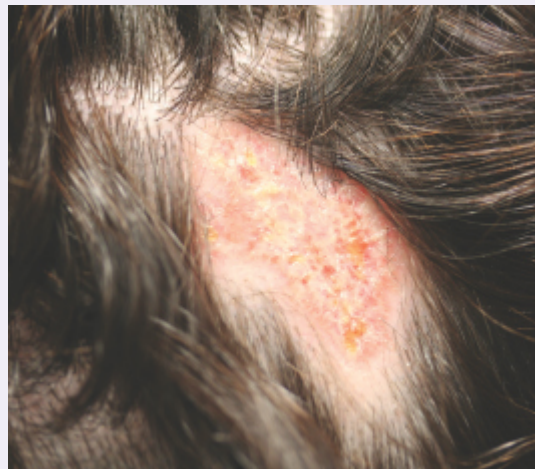

Discoid lupus scarring alopecia

Hair Shaft Disorders

Patients with abnormal hair from birth, as in this patient with a genetic condition called monilethrix, should be referred to dermatology.



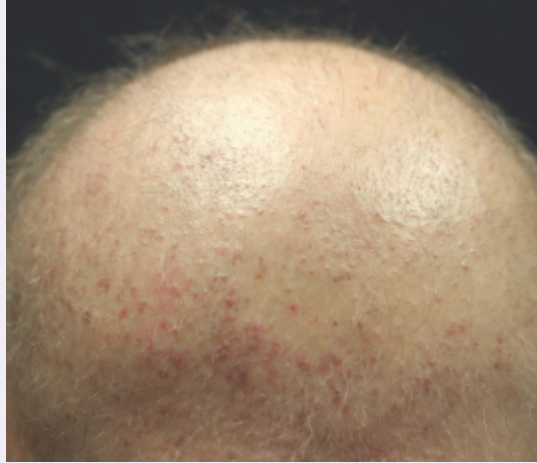

Hair shaft disorder with alternating bands



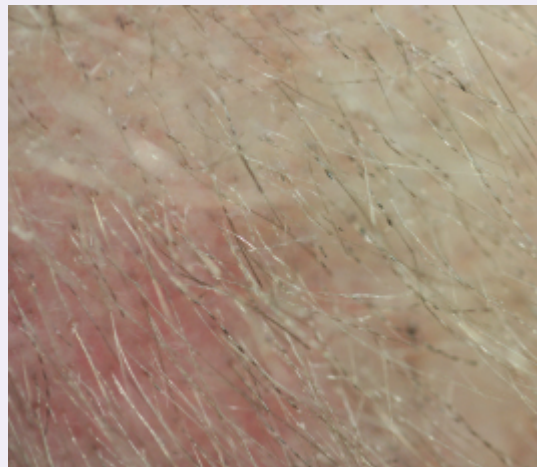

Sources of photo: Alopecia Areata [left]—Goodheart H, Gonzalez M. Goodheart's Photoguide to Common Pediatric and Adult Skin Disorders. 4th ed. Wolters Kluwer; 2016, Appendix Figure 10.

Table 10-9. Findings in or Near the Nails



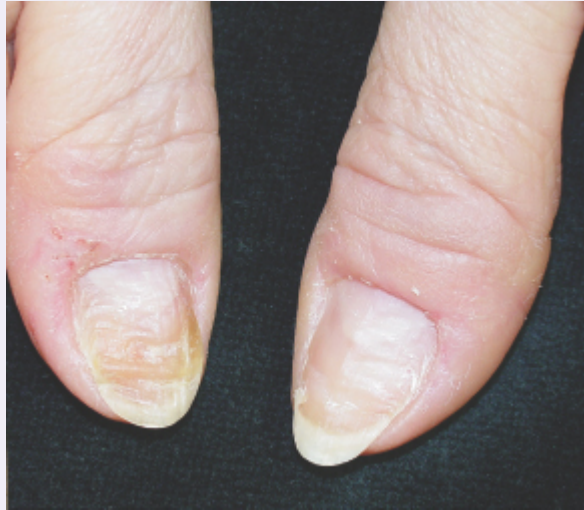

Paronychia

A superficial infection of the proximal and lateral nail folds adjacent to the nail plate. The nail folds are often red, swollen, and tender. Represents the most common infection of the hand, usually from *Staphylococcus aureus* or *Streptococcus* species, and may spread until it completely surrounds the nail plate. Creates a felon (closed-space infection) if it extends into the pulp space of the finger. Arises from local trauma due to nail biting, manicuring, or frequent hand immersion in water. Chronic infections may be related to *Candida*.



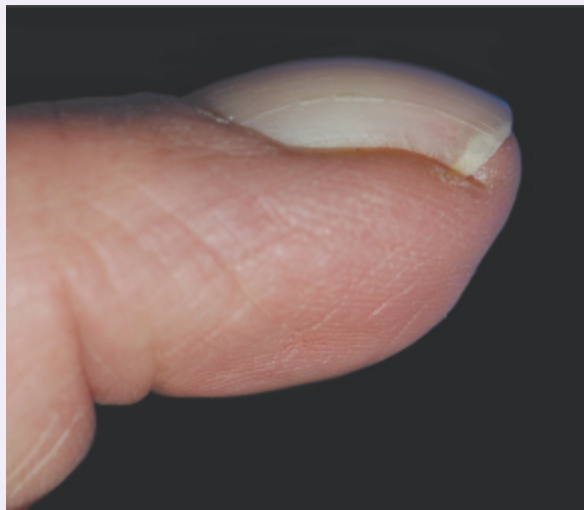

Clubbing of the Fingers

Clinically, a bulbous swelling of the soft tissue at the nail base, with loss of the normal angle between the nail and the proximal nail fold. The angle increases to 180 degrees or more, and the nail bed feels spongy or floating. The mechanism is still unknown but involves vasodilation with increased blood flow to the distal portion of the digits and changes in connective tissue, possibly from hypoxia, changes in innervation, genetics, or a platelet-

derived growth factor from fragments of platelet clumps. Seen in congenital heart disease, interstitial lung disease and lung cancer, inflammatory bowel diseases, and malignancies.



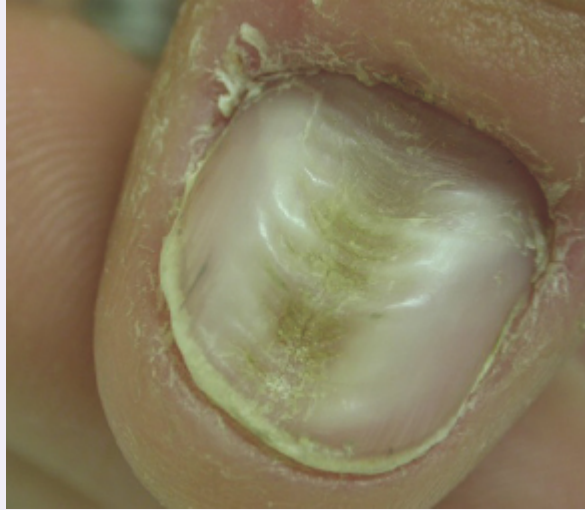

Habit Tic Deformity

There is depression of the central nail with a "Christmas tree" appearance from small horizontal depressions, resulting from repetitive trauma from rubbing the index finger over the thumb or vice versa. Pressure on the nail matrix causes the nail to grow out abnormally. Avoidance of the behavior leads to normal nail growth.



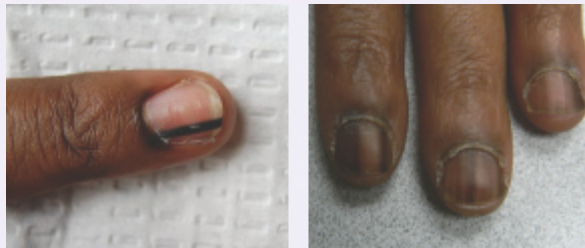

Melanonychia

Melanonychia is caused by increased pigmentation in the nail matrix, leading to a streak as the nail grows out. This may be a normal ethnic variation if found in multiple nails. A thin uniform streak may be caused by a nevus, but a wide streak, especially if growing or irregular, could represent a subungual melanoma.



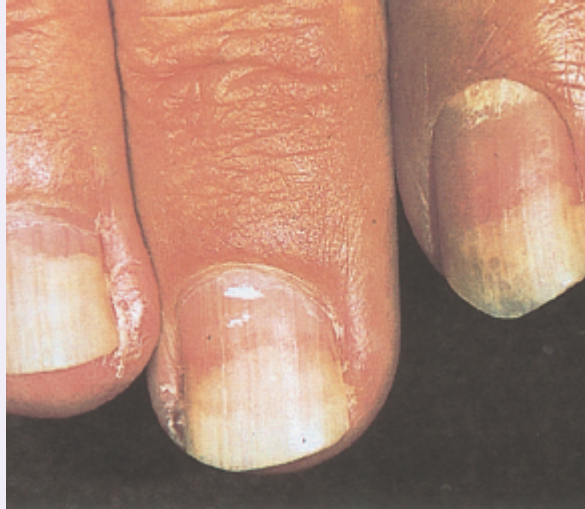

Onycholysis

A painless separation of the whitened opaque nail plate from the pinker translucent nail bed. Fingernails that extend past the fingertip are more likely to result in the traumatic shearing forces that produce onycholysis. Starts distally and progresses proximally, enlarging the free edge of the nail. Local causes include trauma from excess manicuring, psoriasis, fungal infection, and allergic reactions to nail cosmetics. Systemic causes include diabetes, anemia, photosensitive drug reactions, hyperthyroidism, peripheral ischemia, bronchiectasis, and syphilis.



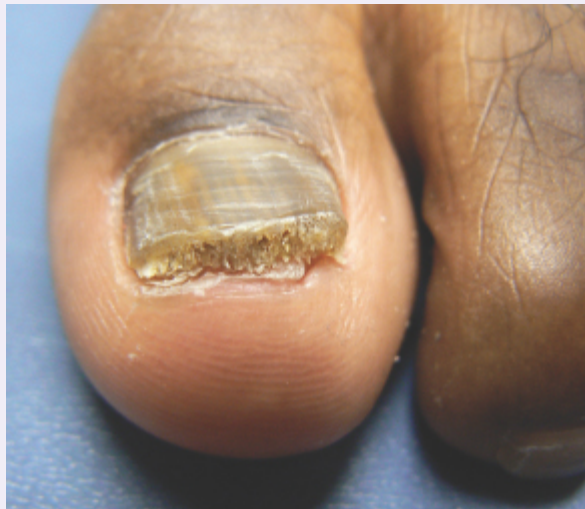

Onychomycosis

The most common cause of nail thickening and subungual debris is onychomycosis, most often from the dermatophyte *Trichophyton rubrum*, but also from other dermatophytes and some molds such as *Alternaria* and *Fusarium* species. Onychomycosis affects 1 in 5 over age 60. The best prevention is to treat and prevent tinea pedis. Only half of all nail dystrophies are caused by onychomycosis, so a positive fungal culture, potassium hydroxide examination, or pathologic evaluation of nail clippings is recommended before treating with oral antifungals.



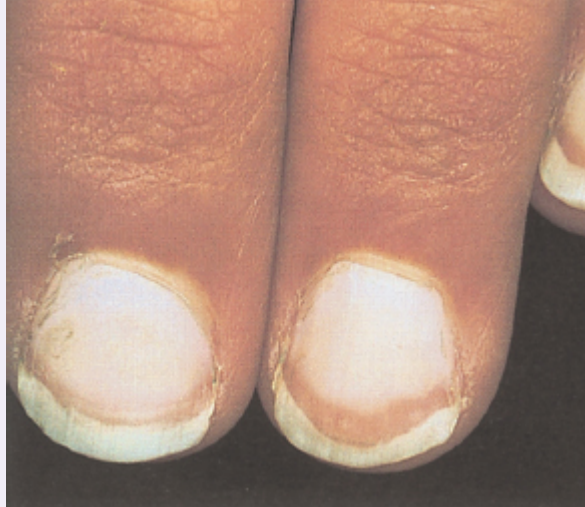

Terry Nails

Nail plate turns white with a ground-glass appearance, a distal band of reddish brown, and obliteration of the lunula. Commonly affects all fingers, although may appear in only one finger. Seen in liver disease, usually cirrhosis, heart failure, and diabetes. May arise from decreased vascularity and increased connective tissue in nail bed.



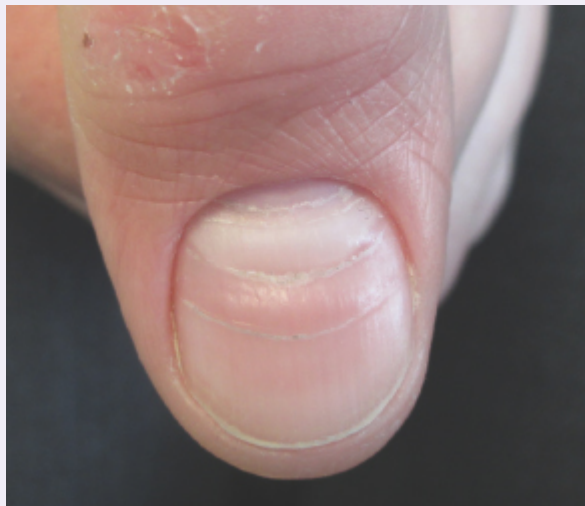

Transverse Linear Depressions (*Beau Lines*)

Transverse depressions of the nail plates, usually bilateral, resulting from temporary disruption of proximal nail growth from systemic illness. Timing of the illness may be estimated by measuring the distance from the line to the nail bed (nails grow approximately 1 mm every 6 to 10 days). Seen in severe illness, trauma, and cold exposure if Raynaud disease is present.



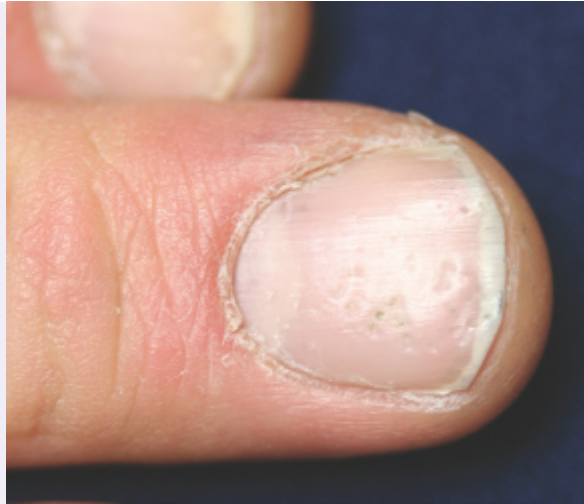

Pitting

Punctate depressions of the nail plate caused by defective layering of the superficial nail plate by the proximal nail matrix. Usually associated with psoriasis but also seen in reactive arthritis, sarcoidosis, alopecia areata, and localized atopic or chemical dermatitis.

Sources of photos: Onycholysis, Terry Nails—Reprinted from Habif TP. Clinical Dermatology: A Color Guide to Diagnosis and Therapy. 2nd ed. CV Mosby; 1990. Copyright © 1990 Elsevier. With permission.

Table 10-10. Systemic Diseases and Associated Skin Findings

Systemic Disease	Associated Findings or Diagnoses
Addison disease	Hyperpigmentation of oral mucosa as well as sun-exposed skin, sites of trauma, and creases of palms and soles
Acquired immune deficiency syndrome	Human papillomavirus, herpes simplex virus, varicella zoster virus, cytomegalovirus, molluscum contagiosum, bacterial abscesses, mycobacterium (tuberculosis, leprae, avium) infections, candidiasis, deep fungal infections (cryptococcus, histoplasmosis), oral hairy leukoplakia, Kaposi sarcoma, oral and anal squamous cell carcinoma, acquired ichthyosis, severe psoriasis, severe seborrheic dermatitis, eosinophilic folliculitis
Chagas disease (American trypanosomiasis)	Unilateral conjunctivitis and lid edema associated with preauricular lymphadenopathy
Chronic renal disease	Pallor, xerosis, uremic frost, pruritus, “half and half” nails,

	calciophylaxis.
CREST syndrome	Calcinosis, Raynaud phenomenon, sclerodactyly, matted telangiectasias of face and hands (palms)
Crohn disease	Erythema nodosum, pyoderma gangrenosum, enterocutaneous fistulas, aphthous ulcers
Cushing disease	Striae, atrophy, purpura, ecchymoses, telangiectasias, acne, moon facies, buffalo hump, hypertrichosis
Dermatomyositis	Violaceous erythema as macules, patches or papules in periocular region (heliotrope), on interphalangeal joints (Gottron sign), and on upper back and shoulders (shawl sign); poikiloderma in sun-exposed areas; periungual telangiectasia, ragged cuticles (Samitz sign)
Diabetes	Pruritus, diabetic dermopathy, acanthosis nigricans, candidiasis, neuropathic ulcers, necrobiosis lipoidica, eruptive xanthomas
Disseminated intravascular coagulation	Purpura, petechiae, hemorrhagic bullae, induration, necrosis
Dyslipidemias	Xanthomas (tendon, eruptive, and tuberous), xanthelasma (may also occur in healthy people)
Gonococcemia	Purple to gray macules, papules or hemorrhagic pustules distributed over acral and periarticular surfaces
Hemochromatosis	Skin bronzing and hyperpigmentation
Hyperthyroidism	Warm, moist, soft, and velvety skin; thin and fine hair; alopecia; vitiligo; pretibial myxedema (in Graves disease); hyperpigmentation (local or generalized)
Hypothyroidism	Dry, rough, and pale skin; coarse and brittle hair; myxedema; alopecia (lateral third of the eyebrows to diffuse); skin cool to touch; thin and brittle nails
Infective endocarditis	Janeway lesions, Osler nodes, splinter hemorrhages, petechiae
Kawasaki disease	Mucosal erythema (lips, tongue, and pharynx), strawberry tongue, cherry red lips, polymorphous rash (primarily on trunk), erythema of palms and soles with later desquamation of fingertips
Leukemia/lymphoma	Pallor, exfoliative erythroderma, nodules, petechiae, ecchymoses, pruritus, vasculitis, pyoderma gangrenosum, bullous diseases

Leukocytoclastic vasculitis (postcapillary venules)	Palpable purpura, purpuric wheals, hemorrhagic bullae in dependent areas
Liver disease	Jaundice, spider angiomas and other telangiectasias, palmar erythema, Terry nails, pruritus, purpura, caput medusae
Lymphogranuloma venereum	Lymphadenopathy above and below Poupart ligament (groove sign)
Medium vessels vasculitides (e.g., polyarteritis nodosa, granulomatosis with polyangiitis, eosinophilic granulomatosis with polyangiitis, microscopic polyangiitis)	Livedo racemosa, purpuric nodules, ulcers
Meningococcemia	Angular or stellate purpuric patches and plaques with gunmetal gray center. Progresses to ecchymoses, bullae, necrosis
Neurofibromatosis 1 (von Recklinghausen syndrome)	Neurofibromas, café-au-lait spots, freckling in the axillae (Crowe sign), plexiform neurofibroma
Pancreatic carcinoma	Panniculitis, migratory thrombophlebitis (Trousseau sign)
Pancreatitis (hemorrhagic)	Bruising and induration over the costovertebral angle (Grey Turner sign), Cullen sign, panniculitis
Porphyria cutanea tarda	Photosensitivity with bullae and skin fragility on dorsal hands and forearms; bullae rupture and heal with scarring and milia; hypertrichosis of the face; bronzing of skin when associated with hemochromatosis
Pyoderma gangrenosum	Painful pustule quickly progressing to ragged ulcer with sharply marginated violaceous border and undermined edges
Rocky Mountain spotted fever	Pink or reddish papules progressing to purpuric papules; starts on wrists and ankles and spreads to palms and soles and then to trunk and face
Sarcoidosis	Red-brown plaques, often annular, typically involving the head and neck and especially the nose and ears; may show apple jelly color with dermoscopy
Systemic lupus erythematosus	Malar erythema (mid cheeks, spans bridge of nose), relative sparing of nasolabial folds, periungual erythema, interphalangeal

Table 10-11. Acne Vulgaris—Primary and Secondary Lesions

Acne vulgaris is the most common cutaneous disorder in the United States, affecting more than 85% of adolescents.³³ Acne is a disorder of the pilosebaceous unit that involves proliferation of the keratinocytes at the opening of the follicle; increased production of sebum, stimulated by androgens, which combines with keratinocytes to plug the follicular opening; growth of *Propionibacterium acnes*, an anaerobic diphtheroid normally found on the skin; and inflammation from bacterial activity and release of free fatty acids and enzymes from activated neutrophils. Cosmetics, humidity, heavy sweating, and stress are contributing factors. Most recommendations for treatment of acne are divided along its morphologic subdivisions: comedonal (mild), inflammatory (moderate), and nodulocystic (severe).

Lesions appear in areas with the greatest number of sebaceous glands, namely the face, neck, chest, upper back, and upper arms. They may be primary, secondary, or mixed.

Primary Lesions



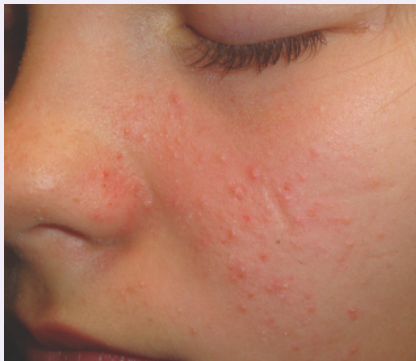

Mild Acne: Open and closed comedones, occasional papules

Secondary Lesions



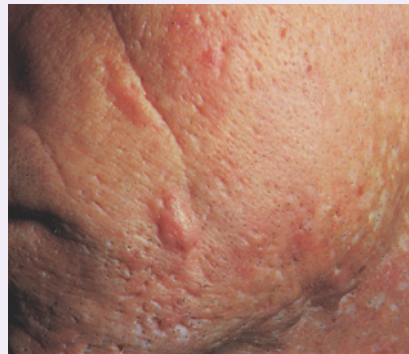

Acne with Pitting and Scars



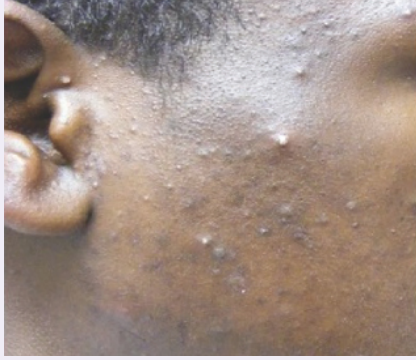

Moderate Acne: Comedones, papules, pustules



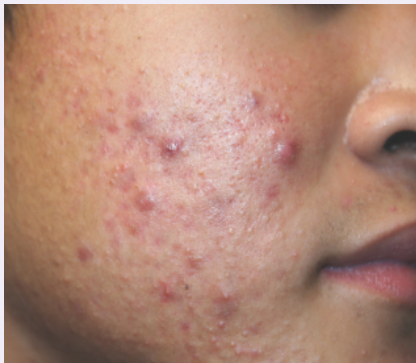

Severe Cystic Acne

Table 10-12. Signs of Sun Damage

Sun damage is one of the most important clues that a patient is at risk of skin cancer. Study carefully the following indicators of sun damage accrued throughout life. These indicators should prompt close inspection for *pink lesions* that are possible basal cell carcinomas; rough or keratotic lesions that may be actinic keratoses or squamous cell carcinomas; or asymmetric, multicolored, or changing lesions that could be melanoma. Counsel affected patients about proper sun protection, not only for themselves but for their families.



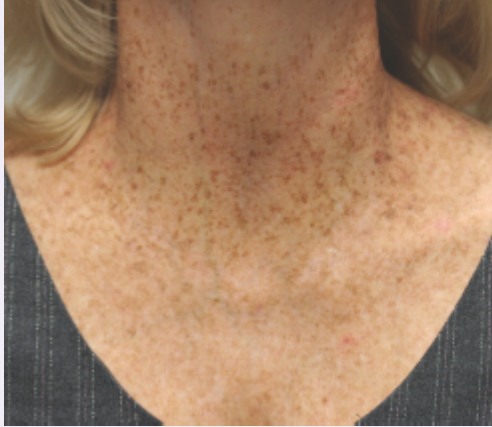

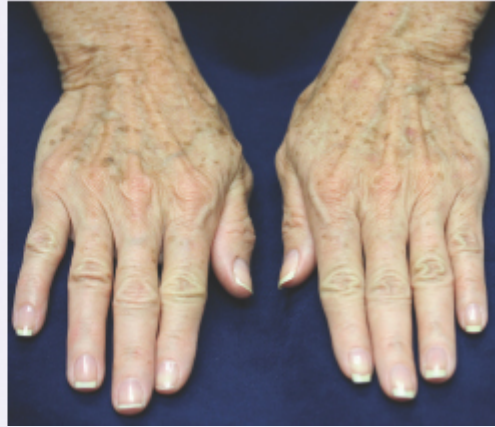

Solar Lentigo: Bilaterally symmetric brown macules located on sun-exposed skin, including the face, shoulders, and arms and hands



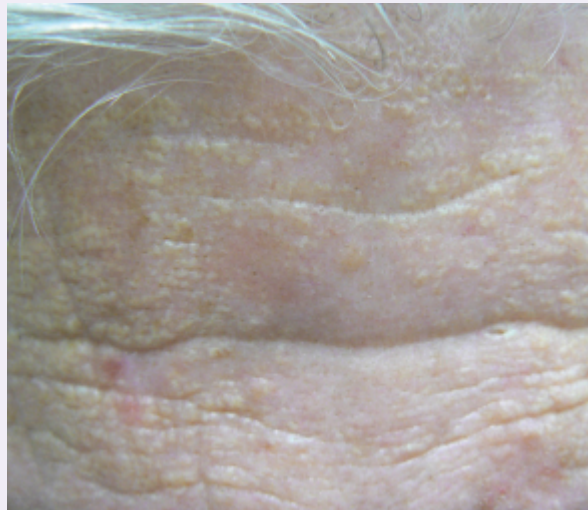

Solar Elastosis: Yellowish white macules or papules in sun-exposed skin, especially on the forehead



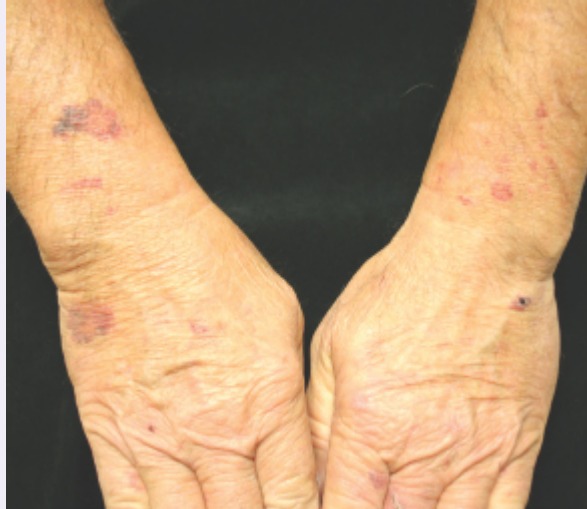

Actinic Purpura: Ecchymoses limited to the dorsal forearms and hands but not extending above the “shirt sleeve” line on the upper arm



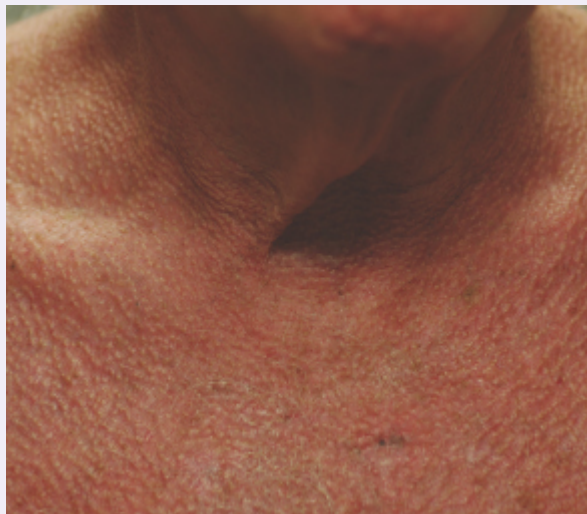

Poikiloderma: Red patches in sun-damaged areas, especially the V of the neck, and lateral neck (usually sparing the shadow inferior to the chin) with fine telangiectasias, and both hyper- and hypopigmentations



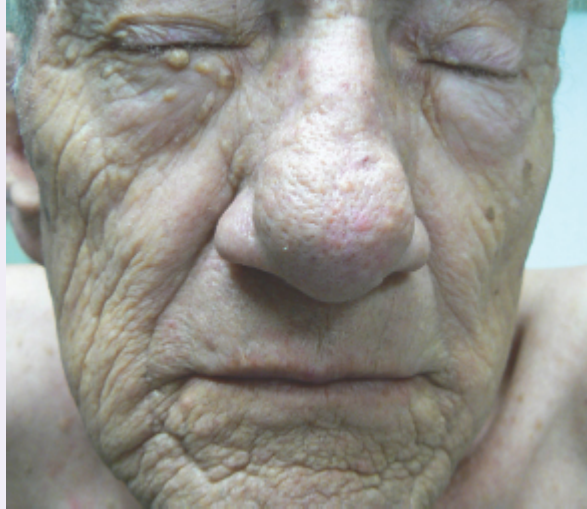

Wrinkles: Increased sun damage and tanning leads to deeper wrinkles at an earlier age



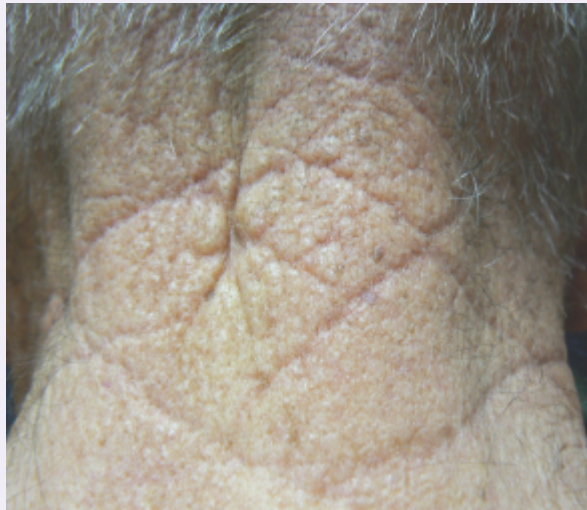

Cutis Rhomboidalis Nuchae: Deep wrinkles on the posterior neck that “crisscross”

Table 10-13. Pressure Injuries

A pressure injury is localized damage to the skin and underlying soft tissue usually over a bony prominence or related to a medical or other device. The injury can present as intact skin or an open ulcer and may be painful. The injury occurs as a result of intense and/or prolonged pressure or pressure in combination with shear. The tolerance of soft tissue for pressure and shear may also be affected by microclimate, nutrition, perfusion, comorbidities, and condition of the soft tissue.

Pressure injuries or ulcers usually develop over bony prominences subject to unrelieved pressure, resulting in ischemic damage to underlying tissue. Prevention is important: Inspect the skin thoroughly for early warning signs of erythema that still blanches with pressure, especially in patients with risk factors. Pressure injuries form most commonly over the sacrum, ischial tuberosities, greater trochanters, and heels.

A commonly applied staging system, based on depth of destroyed tissue, is illustrated below. Note that necrosis or eschar must be debrided before injuries can be staged. They may not progress sequentially through the four stages.

Address the patient's overall health, including comorbid conditions such as vascular disease, diabetes, immune deficiencies, collagen vascular disease, malignancy, psychosis, or depression; nutritional status; pain and level of analgesia; risk for recurrence; psychosocial factors such as learning ability, social supports, and lifestyle; and evidence of polypharmacy, overmedication, or abuse of alcohol, tobacco, or illicit drugs.³⁴

RISK FACTORS FOR PRESSURE INJURIES

- Decreased mobility, especially if accompanied by increased pressure or movement causing friction or shear stress
- Decreased sensation, from brain or spinal cord lesions or peripheral nerve disease

Stage 1 Pressure Injury: Nonblanchable Erythema of Intact Skin



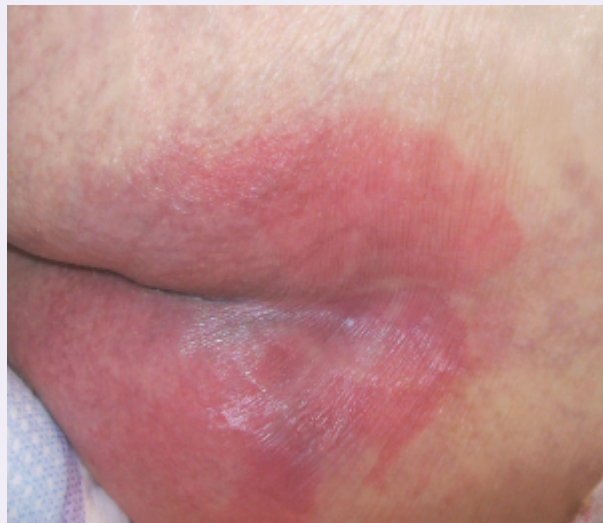

Intact skin with a localized area of nonblanchable erythema, which may appear differently in darkly pigmented skin. Presence of blanchable erythema or changes in sensation, temperature, or firmness may precede visual changes. Color changes do not include purple or maroon discoloration; these may indicate deep tissue pressure injury.

- Decreased blood flow from hypotension or microvascular disease such as diabetes or atherosclerosis
- Fecal or urinary incontinence
- Presence of fracture
- Poor nutritional status or low albumin

Stage 2 Pressure Injury: Partial-Thickness Skin Loss with Exposed Dermis



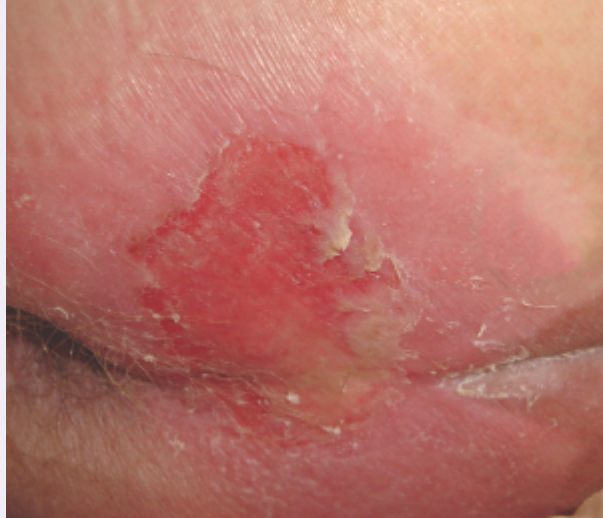

Partial-thickness loss of skin with exposed dermis. The wound bed is viable, pink or red, moist, and may also present as an intact or ruptured serum-filled blister. Adipose (fat) is not visible and deeper tissues are not visible. Granulation tissue, slough, and eschar are not present. These injuries commonly result from adverse microclimate and shear in the skin over the pelvis and shear in the heel. This stage should not be used to describe moisture-associated skin damage (MASD) including incontinence-associated dermatitis (IAD), intertriginous dermatitis (ITD), medical adhesive-related skin injury (MARS), or traumatic wounds (skin tears, burns, abrasions).

RISK FACTORS FOR PRESSURE INJURIES

Stage 3 Pressure Injury: Full-Thickness Skin Loss



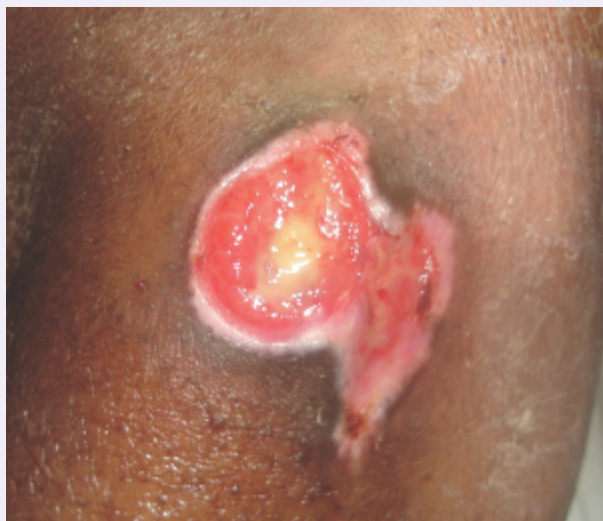

Full-thickness loss of skin, in which adipose (fat) is visible in the ulcer and granulation tissue and epibole (rolled wound edges) are often present. Slough and/or eschar may be visible. The depth of tissue damage varies by anatomical location; areas of significant

adiposity can develop deep wounds. Undermining and tunneling may occur. Fascia, muscle, tendon, ligament, cartilage and/or bone are not exposed. If slough or eschar obscures the extent of tissue loss, this is an unstageable pressure injury.

Unstageable Pressure Injury: Obscured Full-Thickness Skin and Tissue Loss

Full-thickness skin and tissue loss in which the extent of tissue damage within the ulcer cannot be confirmed because it is obscured by slough or eschar. If slough or eschar is removed, a stage 3 or stage 4 pressure injury will be revealed. Stable eschar (i.e., dry, adherent, intact without erythema or fluctuance) on the heel or ischemic limb should not be softened or removed.

Stage 4 Pressure Injury: Full-Thickness Skin and Tissue Loss



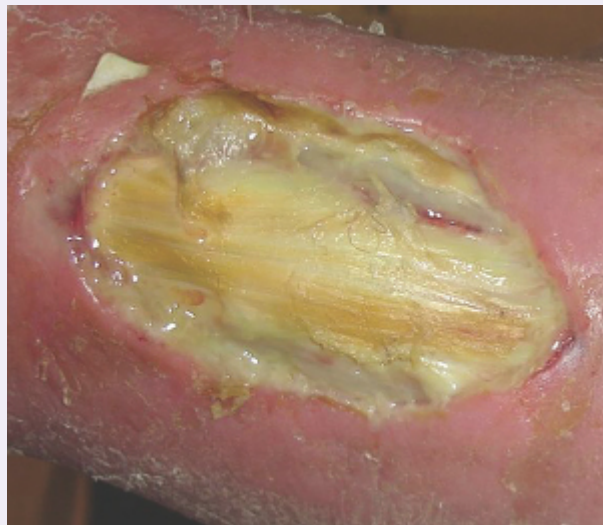

Full-thickness skin and tissue loss with exposed or directly palpable fascia, muscle, tendon, ligament, cartilage, or bone in the ulcer. Slough and/or eschar may be visible. Epibole (rolled edges), undermining and/or tunneling often occur. Depth varies by anatomical location. If slough or eschar obscures the extent of tissue loss, this is an unstageable pressure injury.

Deep Tissue Pressure Injury: Persistent Nonblanchable Deep Red, Maroon, or Purple Discoloration

Intact or nonintact skin with localized area of persistent nonblanchable deep red, maroon, purple discoloration or epidermal separation revealing a dark wound bed or blood-filled blister. Pain and temperature change often precede skin color changes. Discoloration may appear differently in darkly pigmented skin. This injury results from intense and/or prolonged pressure and shear forces at the bone–muscle interface. The wound may evolve rapidly to reveal the actual extent of tissue injury or may resolve without tissue loss. If necrotic tissue, subcutaneous tissue, granulation tissue, fascia, muscle or other underlying structures are visible, this indicates a full-thickness pressure injury (unstageable, stage 3, or stage 4). Do not use DTPI to describe vascular, traumatic, neuropathic, or dermatologic conditions.

Source: Used with permission of National Pressure Injury Advisory Panel, Westford, MA.

REFERENCES

1. Coulson IH, Benton EC, Ogden S. Diagnosis of skin disease. In: Griffiths C, Barker J, Bleiker T, Chalmers R, Creamer D, eds. *Rook's Textbook of Dermatology*. 9th ed. United Kingdom: Wiley-Blackwell, Oxford; 2016.
2. Sidbury R, Kodama S. Atopic dermatitis guidelines: diagnosis, systemic therapy, and adjunctive care. *Clin Dermatol*. 2018;36(5):648–652.
3. Page EH. *Description of Skin Lesions*. Available at <https://www.merckmanuals.com/professional/dermatologic-disorders/approach-to-the-dermatologic-patient/description-of-skin-lesions#v958357>. Accessed October 29, 2018.
4. Mayer JE, Swetter SM, Fu T, et al. Screening, early detection, education, and trends for melanoma: current status (2007-2013) and future directions: part I. Epidemiology, high-risk groups, clinical strategies, and diagnostic technology. *J Am Acad Dermatol*. 2014;71(4):599.e1–599.e12; quiz 610, 599.e12.
5. Zalaudek I, Kittler H, Marghoob AA, et al. Time required for a complete skin examination with and without dermoscopy: a prospective, randomized multicenter study. *Arch Dermatol*. 2008;144(4):509–513.
6. Mubki T, Rudnicka L, Olszewska M, et al. Evaluation and diagnosis of the hair loss patient: part I. History and clinical examination. *J Am Acad Dermatol*. 2014;71(3):415.e1–415.e15.
7. American Academy of Dermatology, Inc. *How to SPOT Skin Cancer™*. Available at <https://www.aad.org/public/spot-skin-cancer/learn-about-skin-cancer/detect/how-to-spot-skin-cancer>. Accessed October 23, 2018.
8. Edsberg LE, Black JM, Goldberg M, et al. Revised national pressure ulcer advisory panel pressure injury staging system: revised pressure injury staging system. *J Wound Ostomy Continence Nurs*. 2016;43(6):585–597.
9. Robinson JK. Sun exposure, sun protection, and vitamin D. *JAMA*. 2005;294(12):1541–1543.
10. American Cancer Society. *Key Statistics for Basal and Squamous Cell Skin Cancers*. Available at <https://www.cancer.org/cancer/basal-and-squamous-cell-skin-cancer/about/key-statistics.html>. Accessed November 11, 2018.
11. Siegel RL, Miller KD, Jemal A. Cancer statistics, 2018. *CA Cancer J Clin*. 2018;68(1):7–30.
12. Noone AM, Howlander N, Krapcho M, et al. *SEER Cancer Statistics Review, 1975–2015*. Available at https://seer.cancer.gov/csr/1975_2015. Accessed November 5, 2018.
13. National Cancer Institute. *Skin Cancer Prevention (PDQ®)-Health Professional Version*. Available at <https://www.cancer.gov/types/skin/hp/skin-prevention-pdq>. Accessed November 11, 2018.
14. El Ghissassi F, Baan R, Straif K, et al. A review of human carcinogens—part D: radiation. *Lancet Oncol*. 2009;10(8):751–752.
15. Boniol M, Autier P, Boyle P, et al. Cutaneous melanoma attributable to sunbed use: systematic review and meta-analysis. *BMJ*. 2012;345:e4757.

16. U.S. Preventive Services Task Force; Grossman DC, Curry SJ, Owens DK, et al. Behavioral counseling to prevent skin cancer: US Preventive Services Task Force Recommendation Statement. *JAMA*. 2018;319(11):1134–1142. Available at <https://www.uspreventiveservicestaskforce.org/Page/Document/UpdateSummaryFinal/skin-cancer-counseling2>. Accessed November 12, 2018.
17. Green AC, Williams GM, Logan V, et al. Reduced melanoma after regular sunscreen use: randomized trial follow-up. *J Clin Oncol*. 2011;29(3):257–263.
18. Green A, Williams G, Neale R, et al. Daily sunscreen application and betacarotene supplementation in prevention of basal-cell and squamous-cell carcinomas of the skin: a randomised controlled trial. *Lancet*. 1999;354(9180):723–729.
19. Lazovich D, Vogel RI, Berwick M, et al. Melanoma risk in relation to use of sunscreen or other sun protection methods. *Cancer Epidemiol Biomarkers Prev*. 2011;20(12):2583–2593.
20. Food and Drug Administration, HHS. Labeling and effectiveness testing; sunscreen drug products for over-the-counter human use. Final rule. *Fed Regist*. 2011;76(117):35620–35665.
21. American Academy of Dermatology. *How Do I Prevent Skin Cancer?* Available at <https://www.aad.org/public/spot-skin-cancer/learn-about-skin-cancer/prevent>. Accessed November 12, 2018.
22. U.S. Preventive Services Task Force; Bibbins-Domingo K, Grossman DC, Curry SJ, et al. Screening for skin cancer: US Preventive Services Task Force Recommendation Statement. *JAMA*. 2016;316(4):429–435. Available at <https://www.uspreventiveservicestaskforce.org/Page/Document/UpdateSummaryFinal/skin-cancer-screening2>. Accessed November 12, 2018.
23. Breitbart EW, Waldmann A, Nolte S, et al. Systematic skin cancer screening in Northern Germany. *J Am Acad Dermatol*. 2012;66(2):201–211.
24. American Academy of Dermatology. *AAD Statement on USPSTF Recommendation on Skin Cancer Screening*. Available at <https://www.aad.org/media/news-releases/aad-statement-on-uspstf>. Accessed November 11, 2018.
25. American Cancer Society. *Skin Exams*. Available at <https://www.cancer.org/cancer/skin-cancer/prevention-and-early-detection/skin-exams.html>. Accessed November 11, 2018.
26. Aitken JF, Janda M, Elwood M, et al. Clinical outcomes from skin screening clinics within a community-based melanoma screening program. *J Am Acad Dermatol*. 2006;54(1):105–114.
27. Weinstock MA, Asgari MM, Eide MJ, et al. *INFORMED Skin Cancer Education Series*. Available at http://www.skinsight.com/info/for_professionals/skin-cancer-detection-informed/skin-cancer-education. Accessed November 11, 2018.
28. Eide MJ, Asgari MM, Fletcher SW, et al. Effects on skills and practice from a web-based skin cancer course for primary care providers. *J Am Board Fam Med*. 2013;26(6):648–657.
29. Abbasi NR, Shaw HM, Rigel DS, et al. Early diagnosis of cutaneous melanoma revisiting the ABCD criteria. *JAMA*. 2004;292(22):2771–2776.
30. Friedman RJ, Rigel DS, Kopf AW. Early detection of malignant melanoma: the role of physician examination and self-examination of the skin. *CA Cancer J Clin*. 1985;35(3):130–151.
31. Daniel Jensen J, Elewski BE. The ABCDEF rule: combining the “ABCDE Rule” and the “Ugly Duckling Sign” in an effort to improve patient self-screening examinations. *J Clin Aesthet Dermatol*. 2015;8(2):15.

32. Kelly JW. Nodular melanoma: how current approaches to early detection are failing. *J Drugs Dermatol*. 2005;4(6):790–793.
33. Kalkhoran S, Milne O, Zalaudek I, et al. Historical, clinical, and dermoscopic characteristics of thin nodular melanoma. *Arch Dermatol*. 2010;146(3):311–318.
34. American Cancer Society. *Key Statistics About Melanoma Skin Cancer*. Available at <http://www.cancer.org/cancer/skincancer-melanoma/detailedguide/melanoma-skin-cancer-key-statistics>. Accessed November 12, 2018.

CHAPTER 11

Head and Neck

The Bates' suite offers these additional resources to enhance learning and facilitate understanding of this chapter:

- *Bates' Pocket Guide to Physical Examination and History Taking*, 9th edition
- *Bates' Visual Guide to Physical Examination* (Vol. 7: Head, Eyes, and Ears and Vol. 8: Nose, Mouth, and Neck)
- thePoint online resources, for students and instructors:
<http://thepoint.lww.com>

This is the introduction to the organ systems and structures in the head and neck. This chapter, as well as the succeeding ones on the eyes, ears, nose, throat, and oral cavity, should be viewed as a unit not only due to their close anatomical proximity and interconnection but also because they have related symptoms. The physical examination of these structures is also performed sequentially. However, for this edition, these structures have been divided into separate chapters so you can learn about their distinct anatomic and physiologic structures individually. Separating the head and neck systems also helps you to understand the clinical data underlying their pathological symptoms.

ANATOMY AND PHYSIOLOGY

Head

Regions of the head take their names from the underlying bones of the skull. Knowing this anatomy helps to locate and describe physical findings (see

Figs. 11-1 to 11-3).

Two paired salivary glands lie near the mandible: the *parotid gland*, superficial to and behind the mandible (both visible and palpable when enlarged), and the *submandibular gland*, located deep to the mandible. Feel for the latter as you press your tongue against your lower incisors. Its lobular surface can often be felt against the tightened muscle. The opening of the parotid duct (*Stensen duct*) as well as the submandibular ducts are visible within the oral cavity (see p. 295).

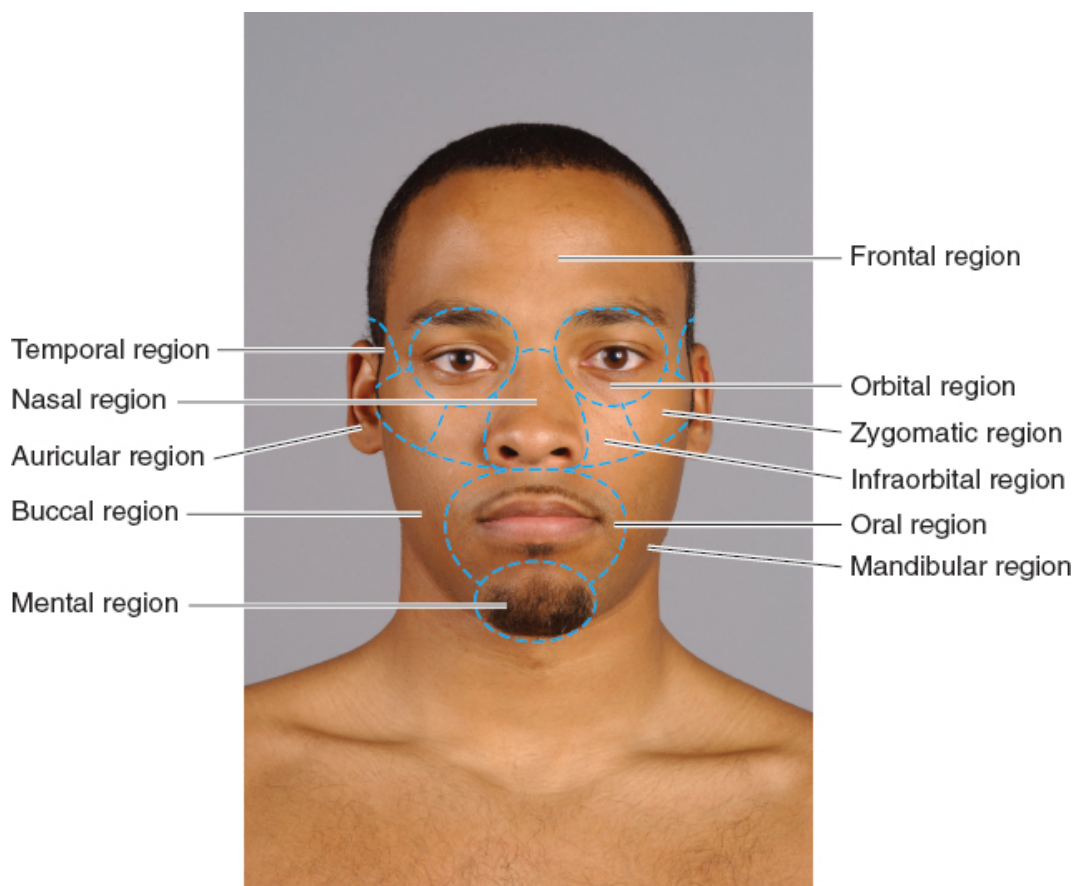

FIGURE 11-1. Surface anatomy of head, anterior view. (From Harrell KM, Dudek RW. *Lippincott® Illustrated Reviews: Anatomy*. Wolters Kluwer; 2019, Fig. 8-23.)

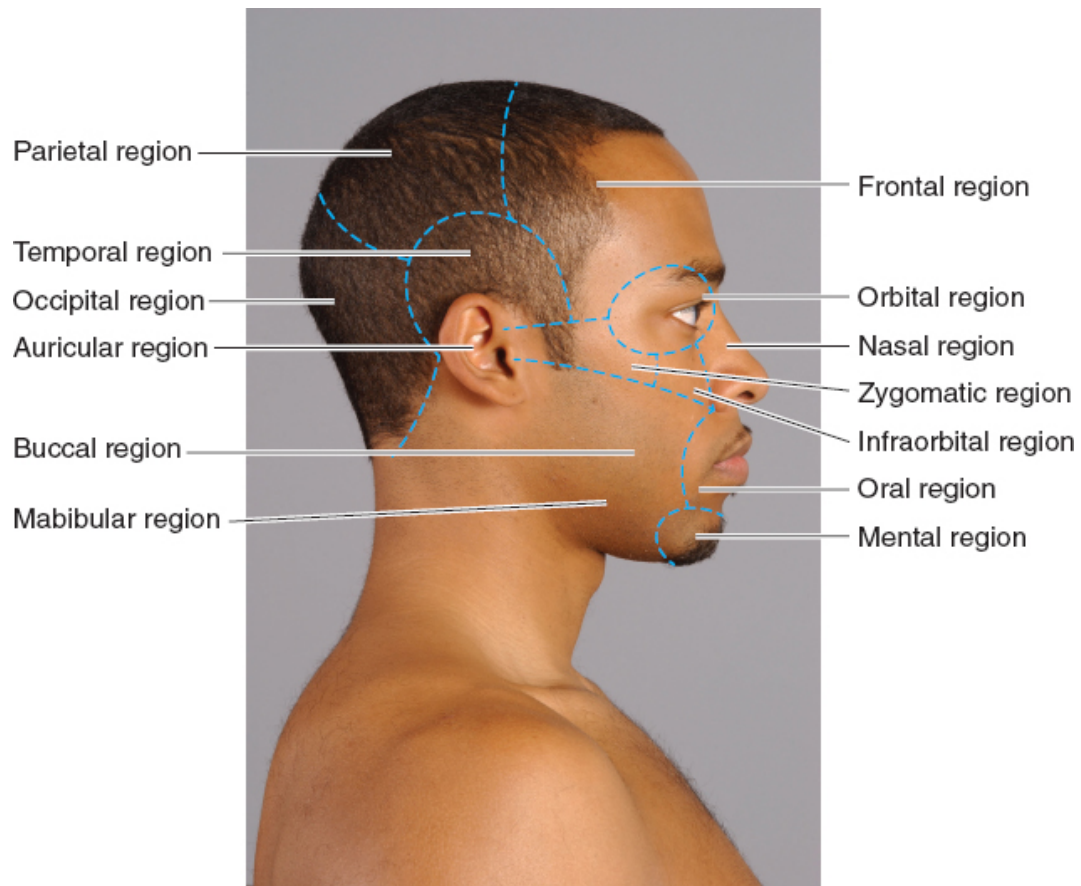

FIGURE 11-2. Surface anatomy of head, right lateral view. (From Harrell KM, Dudek RW. *Lippincott® Illustrated Reviews: Anatomy*. Wolters Kluwer; 2019, [Fig. 8-6.](#))

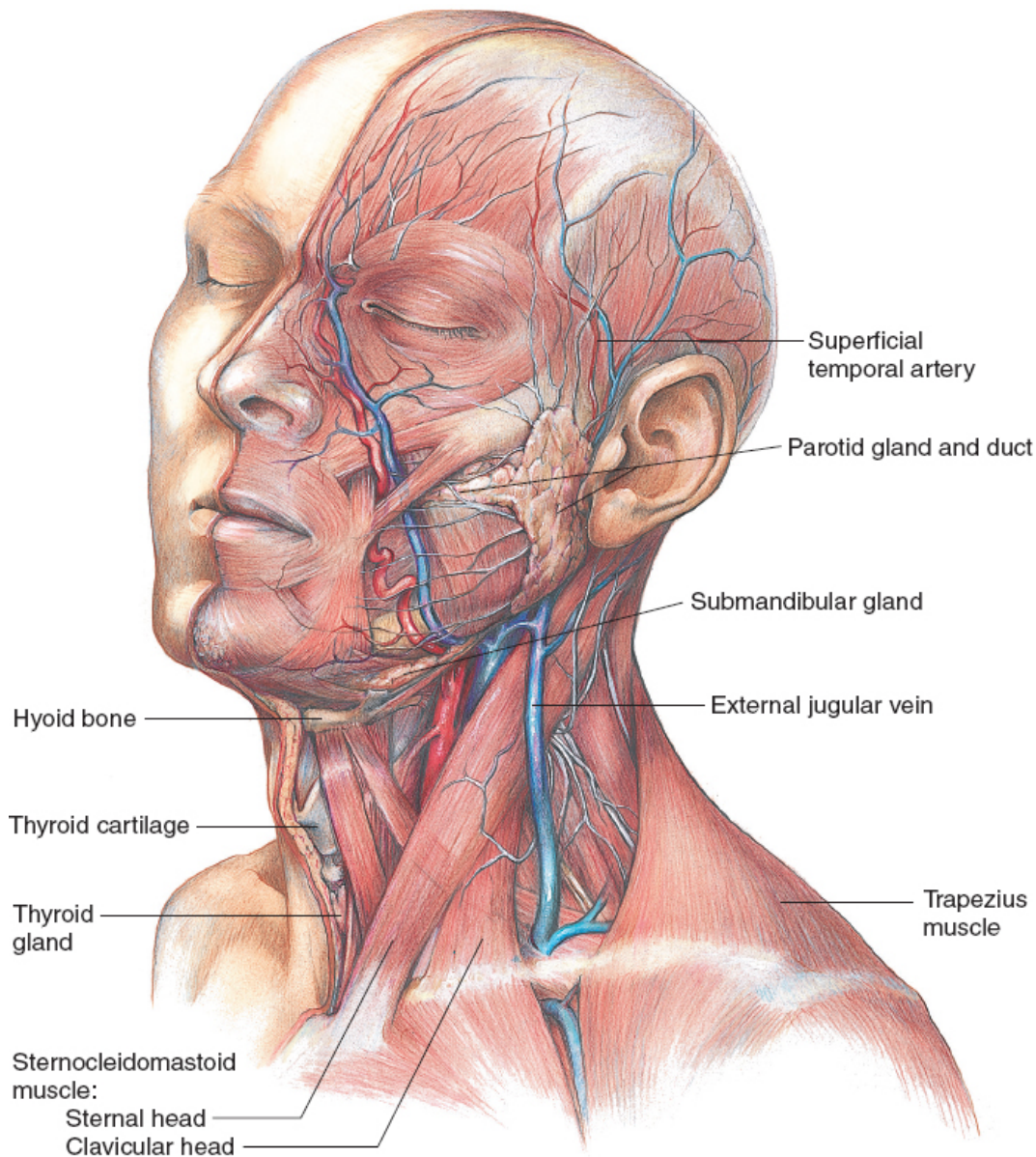

FIGURE 11-3. Anatomy of the head. (From Anatomical Chart Company: Head and Neck Anatomical Chart, 2000.)

The superficial temporal artery passes upward just in front of the ear, where it is readily palpable. In many people, especially thin and elderly ones, the tortuous course of one of its branches can be traced across the forehead.

Neck

For descriptive purposes, divide each side of the neck into two triangles bounded by the sternocleidomastoid (SCM) muscle ([Fig. 11-4](#)). Visualize the

borders of the two triangles as follows:

- *Anterior cervical triangle*: the mandible above, the SCM muscle laterally, and the midline of the neck medially.
- *Posterior cervical triangle*: the SCM muscle, the trapezius, and the clavicle. Note that a portion of the omohyoid muscle crosses the lower portion of this triangle and can be mistaken for a lymph node or mass.

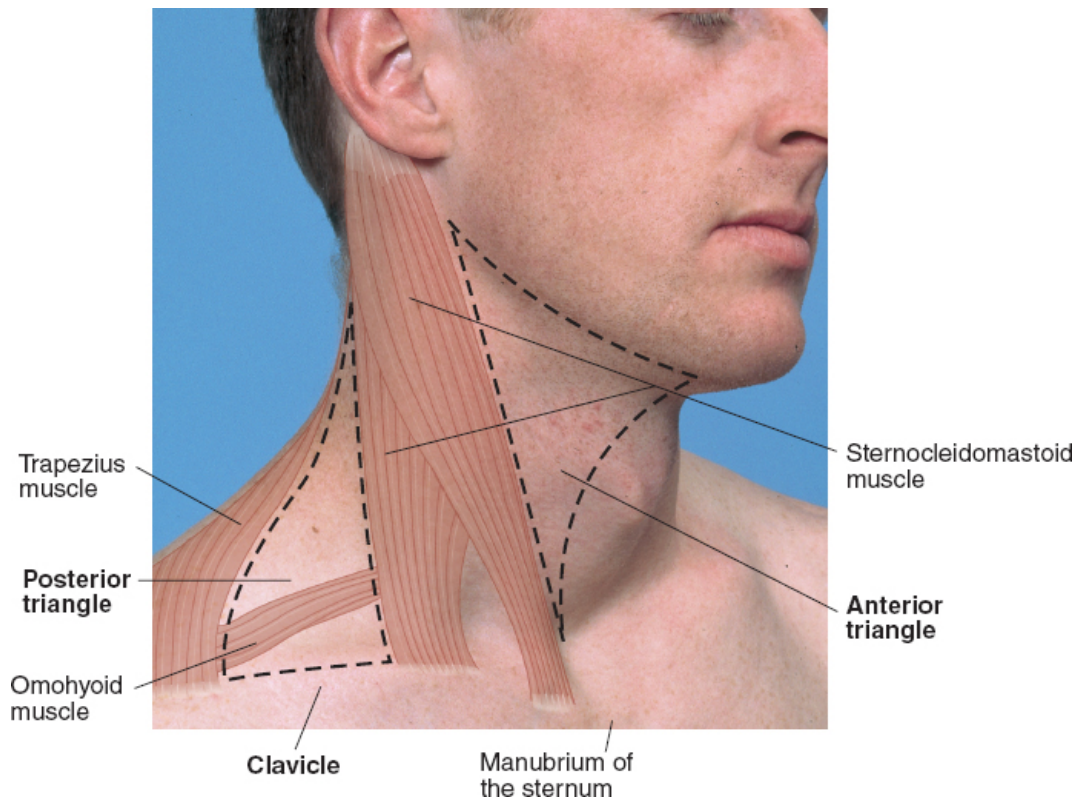

FIGURE 11-4. Anterior and posterior triangles of the neck.

Great Vessels.

Deep to the SCM muscles run the great vessels of the neck: the *carotid artery* and the *internal jugular vein* (Fig. 11-5). The *external jugular vein* passes diagonally over the surface of the SCM muscle and may be helpful when trying to identify the jugular venous pressure (see pp. 499–500).

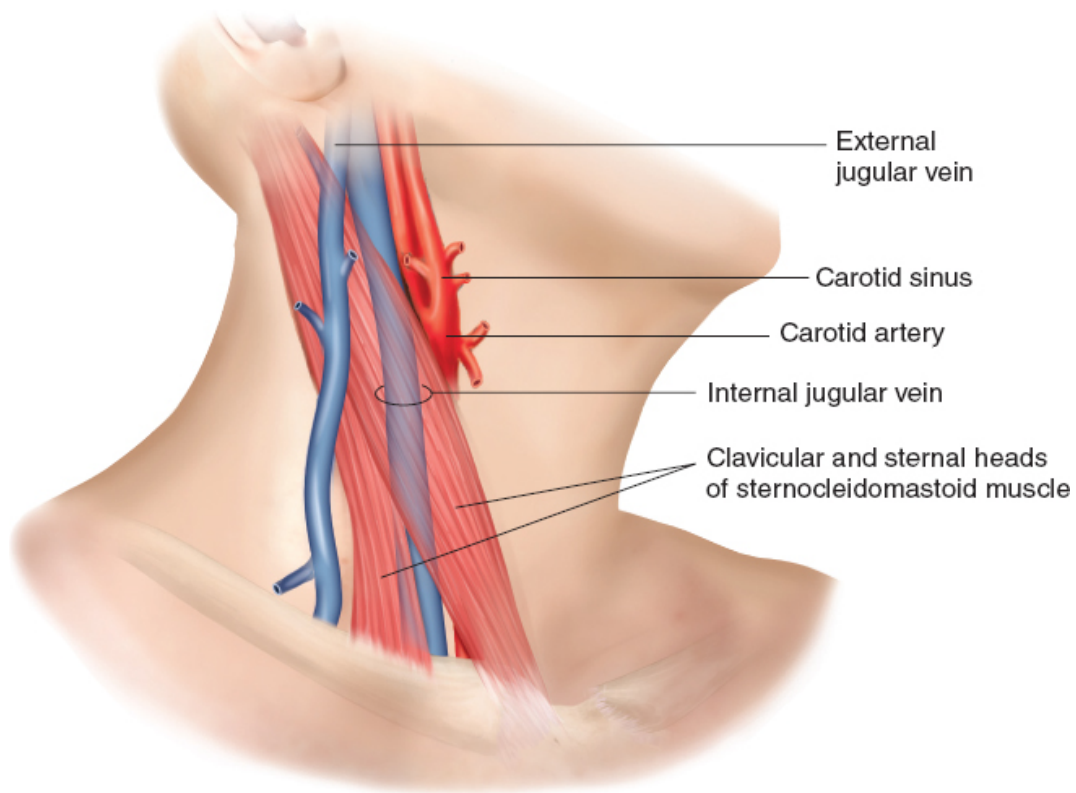

FIGURE 11-5. Great vessels of the neck.

Midline Structures and Thyroid Gland.

Now identify the following midline structures: (1) the mobile hyoid bone just below the mandible; (2) the thyroid cartilage, readily identified by the notch on its superior edge; (3) the cricoid cartilage; (4) the tracheal rings; and (5) the thyroid gland ([Figs. 11-6 and 11-7](#)).

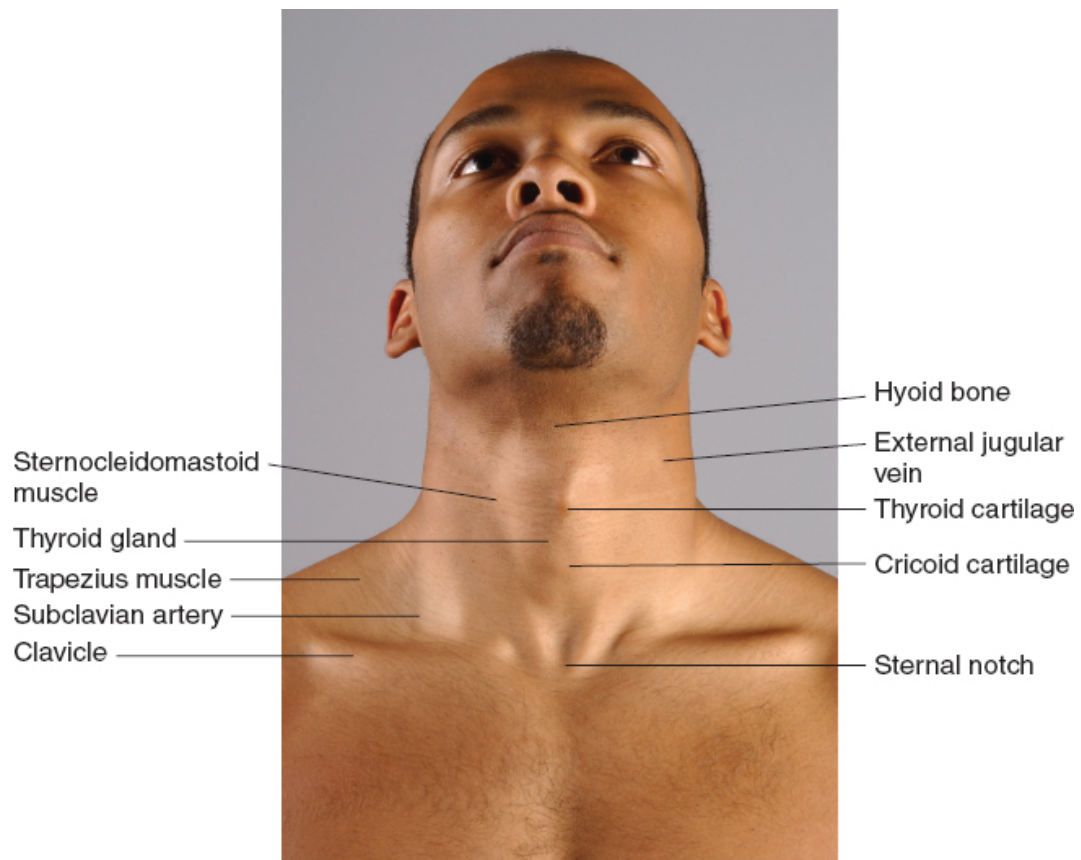

FIGURE 11-6. Surface anatomy of neck, anterior view. (From Surface Anatomy Photography Collection.)

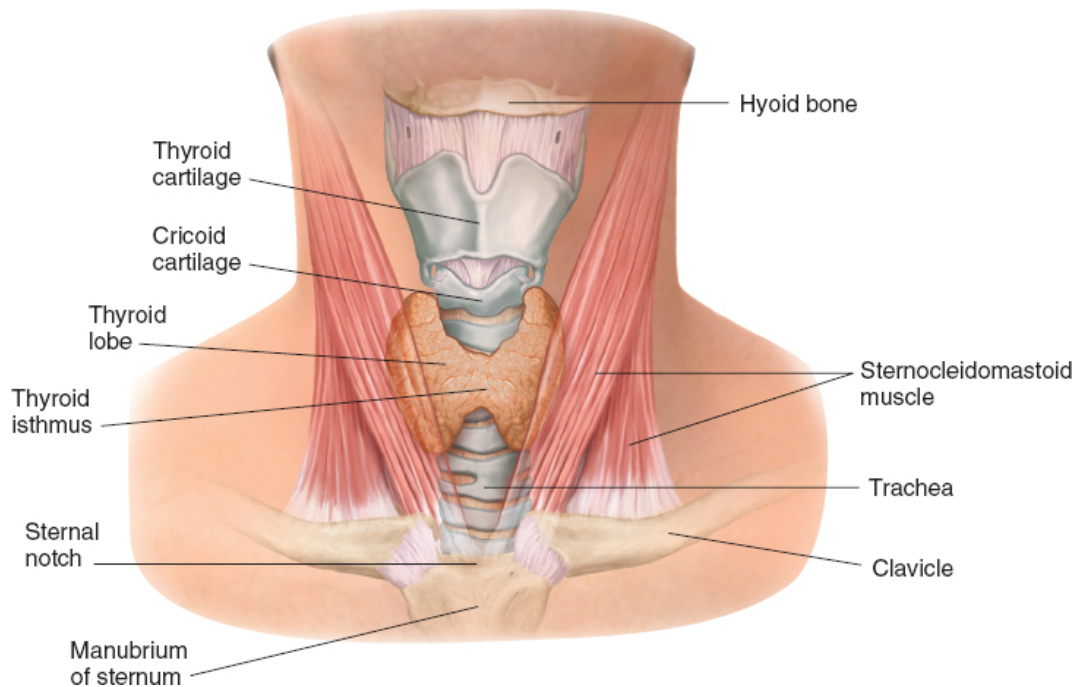

FIGURE 11-7. Midline structures of the neck.

The thyroid gland is usually located above the suprasternal notch. The thyroid isthmus spans the second, third, and fourth tracheal rings just below the cricoid cartilage. The lateral lobes of the thyroid curve posteriorly around the sides of the trachea and the esophagus; each is about 4 cm to 5 cm in length. Except in the midline, the thyroid gland is covered by thin strap-like muscles anchored to the hyoid bone and more laterally by the SCM muscles, which are readily visible.

Lymph Nodes.

The lymph nodes of the head and neck are variably classified. One classification identifies nodes based on specific names of local anatomy as shown in [Figure 11-8](#) together with the directions of lymphatic drainage.¹

- 1. Submental lymph node group**—in the midline a few centimeters behind the tip of the mandible
- 2. Submandibular lymph node group**—midway between the angle and the tip of the mandible
- 3. Preauricular lymph node group**—in front of the ear

- 4. Posterior auricular lymph node group**—superficial to the mastoid process
- 5. Tonsillar (jugulodigastric) lymph node group**—at the angle of the mandible

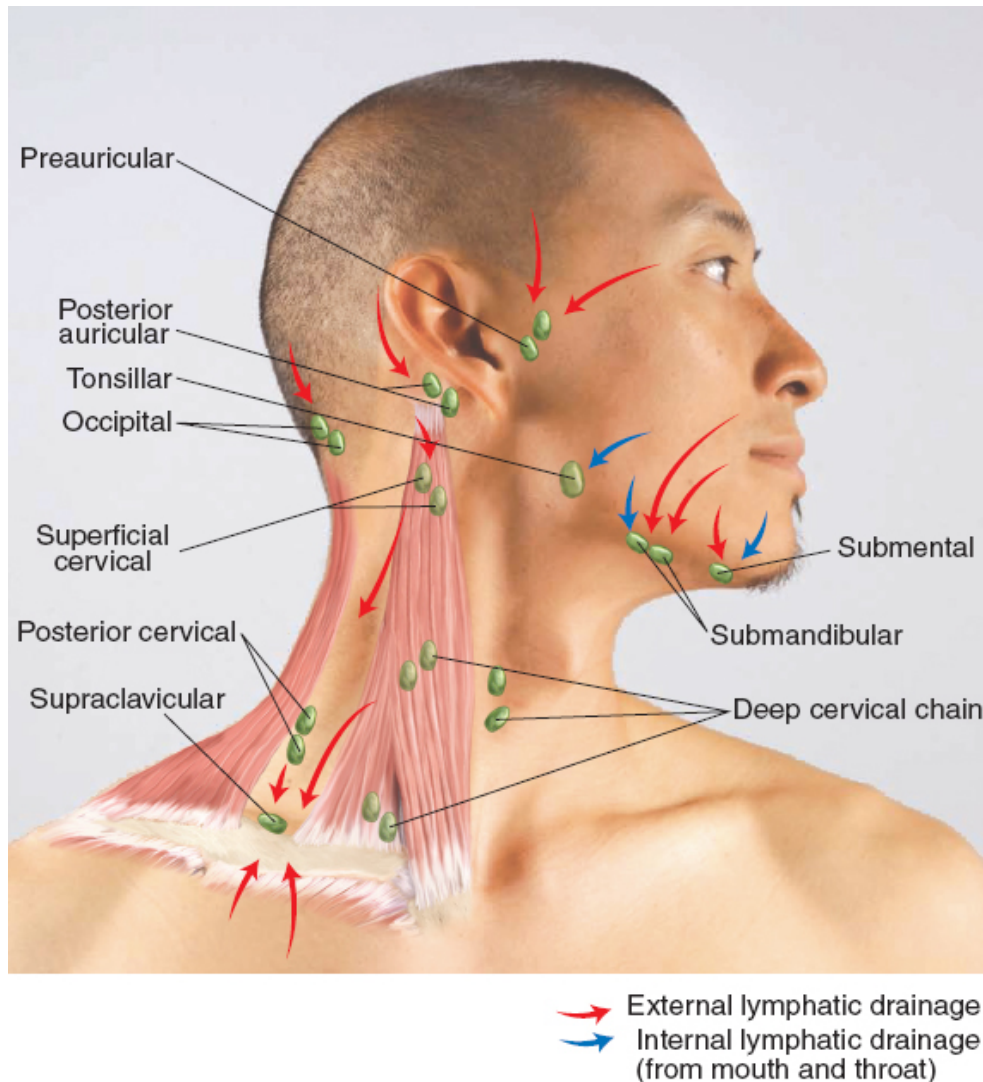

FIGURE 11-8. Lymph nodes of the neck.

- 6. Occipital lymph node group**—at the base of the skull posteriorly
- 7. Anterior superficial cervical lymph node group**—superficial to the SCM muscle

- 8. Posterior cervical lymph node group**—along the anterior edge of the trapezius
- 9. Deep cervical chain lymph node group**—deep to the SCM muscle and often inaccessible to examination
- 10. Supraclavicular lymph node group**—deep in the angle formed by the clavicle and the SCM muscle

The deep cervical chain is largely obscured by the overlying SCM muscle, but at its two extremes, the tonsillar (jugulodigastric) node and supraclavicular nodes may be palpable. The submandibular nodes lie superficial to the submandibular gland and should be differentiated. Nodes are normally round or ovoid, smooth, and smaller than the submandibular gland. The gland is larger and has a lobulated, slightly irregular surface (see p. 343).

Note that the tonsillar, submandibular, and submental nodes drain portions of the mouth and throat as well as the face. [Lymphatic drainage patterns are helpful when assessing possible malignancy or infection.](#) For suspected malignant or inflammatory lesions, look for enlargement of the neighboring regional lymph nodes; when a node is enlarged or tender, look for a source in its nearby drainage area.

HEALTH HISTORY: GENERAL APPROACH

Note that symptoms relating to the head and neck may involve major structures like the sensory organs, cranial nerves (CNs), and major blood vessels, which originate in these two areas. Many of these symptoms represent common benign processes, but sometimes they reflect serious underlying conditions. Careful attention to the interview and physical examination, with a focus on features and findings that do not fit a typical benign pattern, can often distinguish a common condition of the head and neck from serious underlying disease.

Common or Concerning Symptoms

- Neck mass or lump
- Thyroid mass, nodule, or goiter
- Neck pain (See [Chapter 23](#): Musculoskeletal System, pp. 752–753.)
- Headache (See [Chapter 24](#): Nervous System, pp. 852–854.)

Neck Mass or Lump

Ask “Have you noticed any lumps or swollen glands in your neck?” because patients are often more familiar with lay terms than with “lymph nodes.” Other questions you may ask are: “When did you first notice the lump?” “How did you notice it?” “Was it noticed accidentally or told by others?” “Is it painful?” “Any changes to the lump since you first noticed it?” “How does the lump bother you?” “Are there any other symptoms such as discharge, pain in swallowing (dysphagia), difficulty breathing (dyspnea)?” “Have you ever had any other lumps before this?”

A persistent neck mass in an adult older than 40 years should raise a suspicion of malignancy.

Enlarged tender lymph nodes commonly accompany pharyngitis.

Thyroid Mass, Nodule, or Goiter

Assess thyroid function and ask about any enlargement of the thyroid gland, or **goiter**. To evaluate thyroid function, ask about temperature intolerance and sweating. Opening questions include: “Do you prefer hot or cold weather?” “Do you dress more warmly or less warmly than other people?” “What about blankets ... do you use more or fewer than others at home?” “Have you noticed any changes in the texture of your skin?” “Do you perspire more or less than others?” “Any new palpitations or change in weight?” Recall that as people grow older, they sweat less, have less tolerance for cold, and tend to prefer warmer environments.

With goiter, thyroid function may be increased, decreased, or normal; see [Table 11-1](#), Symptoms and Signs of Thyroid Dysfunction, p. 351.

Intolerance to cold, weight gain, dry skin, and slowed heart rate point to hypothyroidism; intolerance to heat, weight loss, moist velvety skin, and palpitations point to possible hyperthyroidism. See [Table 11-1](#), Symptoms and Signs of Thyroid Dysfunction, p. 351.

PHYSICAL EXAMINATION: GENERAL APPROACH

The key in examining the head and neck is knowing and locating your landmarks. Be familiar with the surface anatomy and how the deeper structures are positioned over the underlying skin. You must adequately expose the head and neck up to the clavicles for proper examination. You may have to ask patients to move or tilt their head in certain positions to properly examine the head and neck structures.

Key Components of the Head and Neck Examination

- Examine the hair (quantity, distribution, texture, any pattern of loss).
- Examine the scalp (scaliness, lumps, nevi, lesions).
- Examine the skull (size, contour, deformities, depressions, lumps, tenderness).
- Inspect the skin in the head and face (expression, contours, asymmetry, involuntary movements, edema, masses).
- Palpate the cervical lymph nodes (size, shape, delimitation, mobility, consistency, tenderness).
- Examine the trachea (deviation, breath sounds over it).
- Examine thyroid gland (size, shape, and consistency).

TECHNIQUES OF EXAMINATION

Hair

Because abnormalities under the hair are easily missed, ask if the patient has noticed anything wrong with the scalp or hair. Hairpieces and wigs should be removed. Note hair quantity, distribution, texture, and any pattern of loss. You may see loose flakes of dandruff.

Fine hair is seen in hyperthyroidism, coarse hair in hypothyroidism. Tiny white ovoid granules that adhere to hairs may be nits (lice eggs).

Scalp

Part the hair in several places and look for scaliness, lumps, nevi, and other lesions.

Look for redness and scaling that may indicate seborrheic dermatitis or psoriasis, soft lumps that may be pilar cysts (wens), and pigmented nevi that raise concern of melanoma. See [Table 10-6, Brown Lesions—Melanoma and Its Mimics](#), pp. 318–319.

Skull

Observe the general size and contour of the skull. Inspect for any deformities, depressions, lumps, or tenderness. Learn to recognize the irregularities in a normal skull, such as those near the suture lines between the parietal and occipital bones.

An enlarged skull may signify hydrocephalus or Paget disease of bone. Palpable tenderness or bony step-offs may be present after head trauma.

Face

Note the patient's facial expression and contours. Inspect for asymmetry, involuntary movements, edema, and masses.

See [Table 11-2, Selected Facies](#), p. 352.

Skin

Inspect the skin on the face and head, noting its color, pigmentation, texture, thickness, hair distribution, and any lesions.

Acne is common in adolescents. *Hirsutism* (excessive facial hair) may appear in some women with polycystic ovary syndrome.

Cervical Lymph Nodes

Using the pads of your index and middle fingers, palpate gently in a gentle rotary motion, moving the skin over the underlying tissues in each area. The patient should be relaxed, with the neck flexed slightly forward and, if needed, turned slightly toward the side being examined. You can usually examine both sides at once, noting both the presence of lymph nodes as well as asymmetry. For the submental nodes, however, it is helpful to feel with one hand while bracing the top of the head with the other.

1. **Submental**—palpate in the midline a few centimeters behind the tip of the mandible.
2. **Submandibular**—midway between the angle and the tip of the mandible. These nodes are usually smaller and smoother than the lobulated submandibular gland against which they lie.
3. **Preauricular**—palpate in front of the ear (Fig. 11-9).
4. **Posterior auricular**—palpate behind the ear and superficial to the mastoid process.
5. **Tonsillar (jugulodigastric)**—palpate at the angle of the mandible.
6. **Occipital**—palpate at the base of the skull posteriorly.



FIGURE 11-9. Palpating the preauricular nodes.

A small hard tender “tonsillar node” high and deep between the mandible and the SCM is probably an elongated temporal styloid process.

- 7. Anterior superficial cervical**—palpate for these nodes anterior and superficial to the SCM muscle.
- 8. Posterior cervical**—palpate along the anterior edge of the trapezius by flexing the patient’s neck slightly forward toward the side being examined (Fig. 11-10).
- 9. Deep cervical chain**—deep in the SCM muscle and often inaccessible to examination. Hook your thumb and fingers around either side of the SCM muscle to find them.
- 10. Supraclavicular**—palpate deep in the angle formed by the clavicle and the SCM muscle (Fig. 11-11).

Enlargement of a supraclavicular node, especially on the left (Virchow’s node), suggests possible metastasis from a thoracic or an abdominal malignancy.



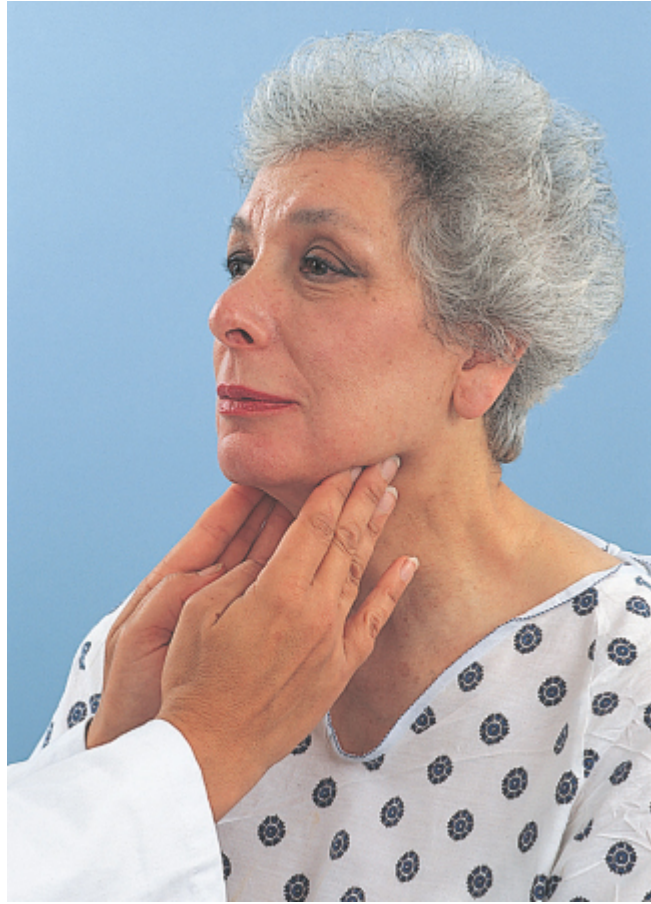

FIGURE 11-10. Palpating the submandibular nodes.

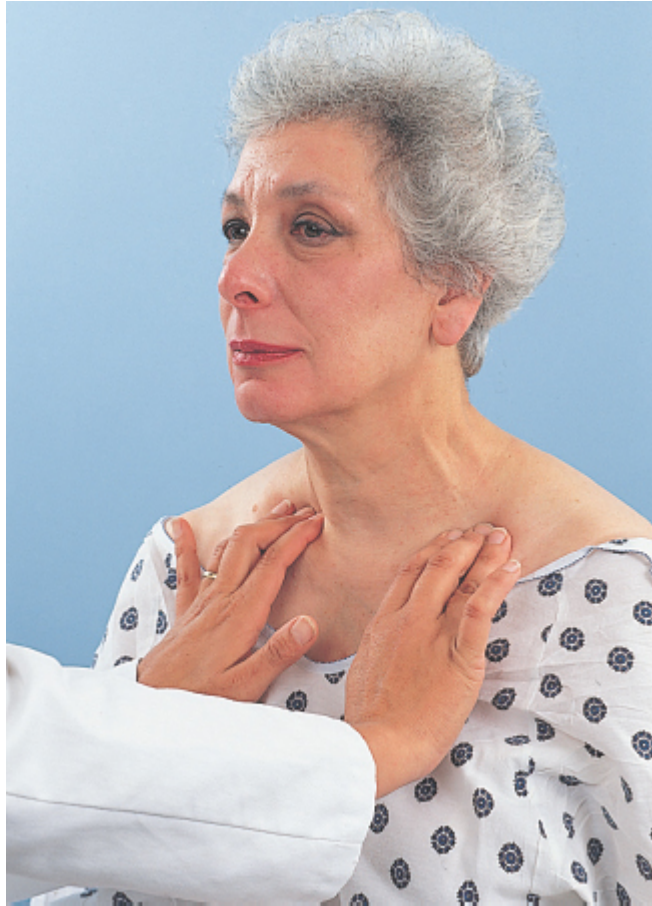

FIGURE 11-11. Palpating the supraclavicular nodes.

Note lymph node *size, shape, delimitation* (discrete or matted together), *mobility, consistency*, and any *tenderness*. Small, mobile, discrete, nontender nodes, sometimes termed “**shotty**,” are frequently found in normal people. Describe enlarged nodes in two dimensions, maximal *length* and *width*, for example, 1 cm × 2 cm.

Tender nodes suggest inflammation; hard or fixed nodes (fixed to underlying structures and not movable on palpation) suggest malignancy.

Also note any overlying *skin changes* (erythema, induration, drainage, or breakdown). **Enlarged or tender nodes, if unexplained, call for (1) re-examination of the regions they drain and (2) careful assessment of lymph nodes in other regions to identify regional from generalized lymphadenopathy.**

Generalized lymphadenopathy is seen in multiple infectious, inflammatory, or malignant conditions such as HIV or AIDS, infectious mononucleosis, lymphoma, leukemia, and sarcoidosis.

Occasionally, you may mistake a band of muscle or an artery for a lymph node. Unlike a muscle or an artery, you should be able to roll a node in two directions: up and down, and side to side. Neither a muscle nor an artery will pass this test.

Trachea

To orient yourself to the neck, identify the thyroid and cricoid cartilages and the trachea below them.

Inspection.

Inspect the trachea for any deviation from its usual midline position. Then *palpate for any deviation*. Place your finger along one side of the trachea and note the space between it and the SCM muscle (Fig. 11-12). Compare it with the other side. The spaces should be symmetric.



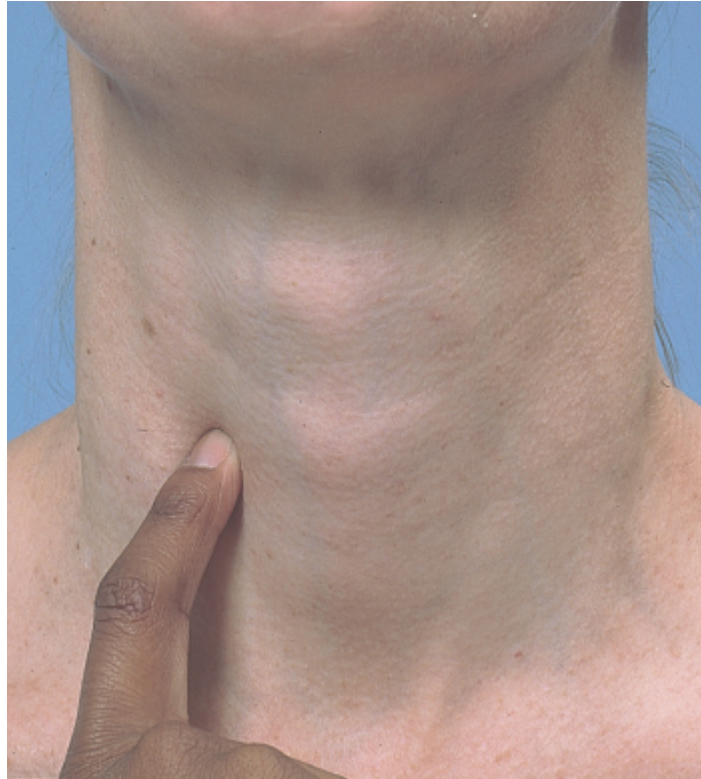

FIGURE 11-12. Palpating the trachea.

Masses in the neck may cause tracheal deviation to one side, raising suspicion of conditions in the thorax such as a mediastinal mass, atelectasis, or a large pneumothorax (see pp. 345–347).

Auscultation.

Auscultate breath sounds over the trachea. This allows subtle counting of the respiratory rate and establishes a point of reference when assessing upper versus lower airway causes of shortness of breath. When assessing shortness of breath, always remember to listen over the trachea for stridor for upper airway etiologies in addition to examining the lungs.

Stridor is an ominous, high-pitched musical sound from severe subglottic or tracheal obstruction that signals a respiratory emergency. Causes include epiglottitis,² foreign body, goiter, and stenosis from placement of an artificial airway. See also [Chapter 15](#), Thorax and Lungs, pp. 462–465.

Thyroid Gland

Inspection.

Inspect the neck for the thyroid gland. Tip the patient's head slightly back. Using tangential lighting directed downward from the tip of the patient's chin, inspect the region below the cricoid cartilage to identify the contours of the gland. The shadowed lower border of the thyroid glands shown here is outlined by arrows (Fig. 11-13).

The patient in Figure 11-14 has a *goiter*, defined as enlargement of the thyroid gland to twice its normal size. Goiters may be simple, without nodules, or multinodular. See Table 11-3, Thyroid Enlargement and Function, p. 353.

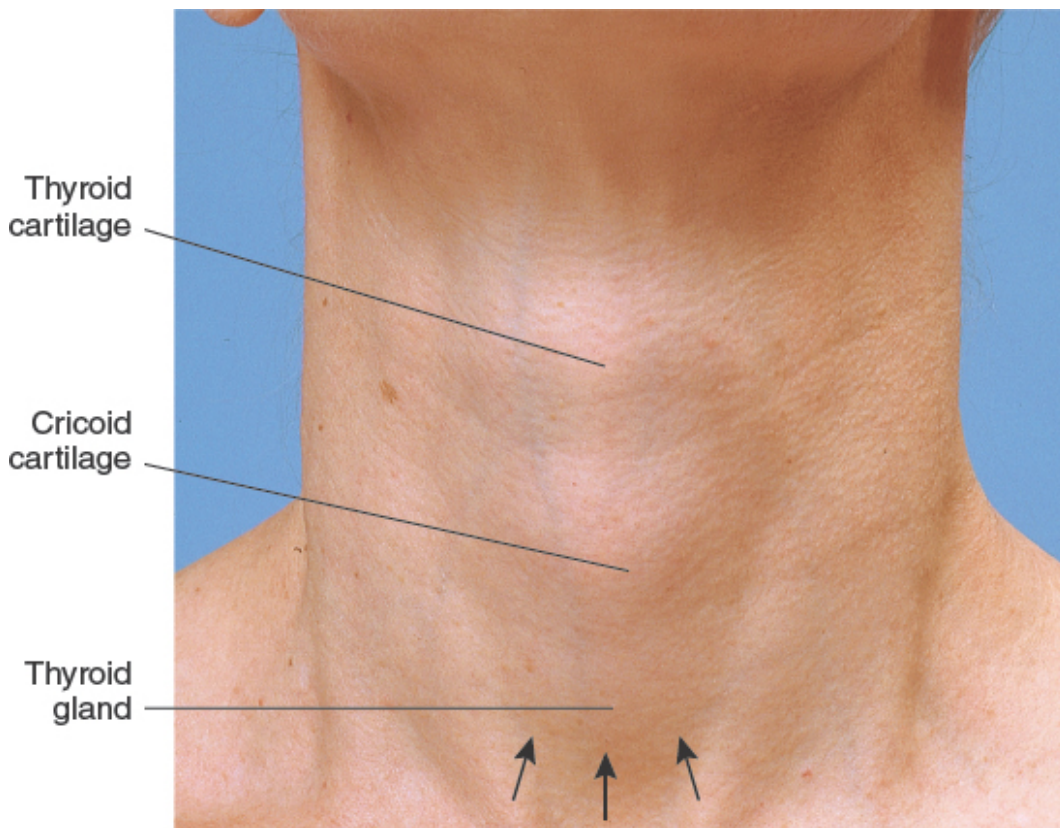

FIGURE 11-13. Thyroid gland position at rest.

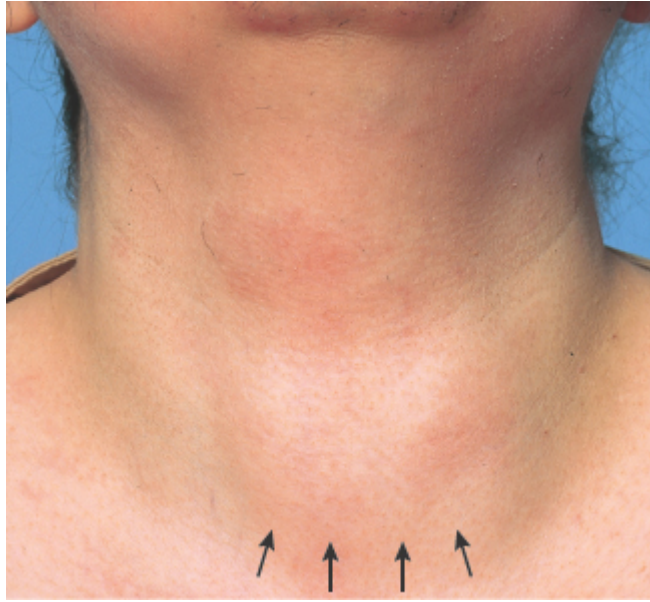

FIGURE 11-14. Thyroid gland with goiter.

Observe the patient swallowing. Ask the patient to sip some water and to extend the neck again and swallow. Watch for upward movement of the thyroid gland, noting its contour and symmetry. The thyroid cartilage, the cricoid cartilage, and the thyroid gland all rise with swallowing and then fall to their resting positions. With swallowing, the lower border of this large gland rises and looks less symmetric.

Confirm your visual observations by palpating the gland outlines as you stand facing the patient. This helps prepare you for the more systematic palpation to follow.

Palpation.

This may seem difficult at first. Use the cues from visual inspection. The thyroid gland is usually easier to palpate in a long slender neck. In shorter necks, hyperextension of the neck may be helpful. If the lower pole of the thyroid gland is not palpable, suspect a retrosternal location. If the thyroid gland is retrosternal, below the suprasternal notch, it is often not palpable.

Palpate the thyroid gland. Find your landmarks—the notched thyroid cartilage and the cricoid cartilage below it. Locate the thyroid isthmus, usually overlying the second, third, and fourth tracheal rings.

Posterior Approach. With the patient seating or standing and you positioned behind the patient, ask the patient to flex the neck slightly forward to relax the SCM muscles. Gently place the fingers of both hands on the patient's neck so that your index fingers are just below the cricoid cartilage (Fig. 11-15). Ask the patient to sip and swallow water as before. Feel for the thyroid isthmus rising up under your finger pads. It is often, but not always, palpable. Find the lateral margin. In a similar fashion, examine the left lobe. The lobes are somewhat harder to feel than the isthmus, so practice is needed. The anterior surface of a lateral lobe is approximately the size of the distal phalanx of the thumb and feels somewhat rubbery. Displace the trachea to the right with the fingers of the left hand; with the right-hand fingers, palpate laterally for the right lobe of the thyroid in the space between the displaced trachea and the relaxed SCM muscle.

Retrosternal goiters can cause hoarseness, shortness of breath, stridor, or dysphagia from tracheal compression; neck hyperextension and arm elevation may cause flushing from compression of the thoracic inlet from the gland itself or from clavicular movement (**Pemberton sign**). More than 85% of goiters are benign.^{3,4}



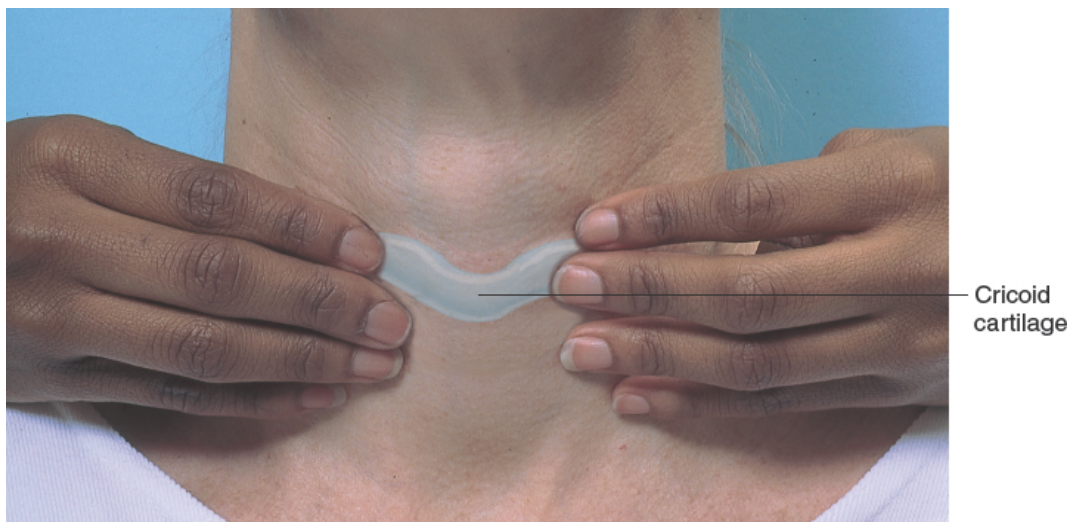

FIGURE 11-15. Palpating the thyroid gland, posterior approach.

Anterior Approach. The patient is examined in the seated or standing position. Attempt to locate the thyroid isthmus by palpating between the

cricoid cartilage and the suprasternal notch. Use one hand to slightly retract the SCM muscle while using the other to palpate the thyroid. Have the patient swallow a sip of water as you palpate, feeling for the upward movement of the thyroid gland.

Note the *size*, *shape*, and *consistency* (soft, firm, or hard) of the gland and identify any nodules or tenderness. In general, benign (or colloid) nodules tend to be more uniform, ovoid structures and are not fixed to surrounding tissue.

The thyroid is soft in Graves disease and may be nodular; it is firm in Hashimoto thyroiditis (though not always uniformly) and malignancy.

The thyroid is tender in thyroiditis.

If the thyroid gland is enlarged, listen over the lateral lobes with a stethoscope to detect a *bruit*, a sound similar to a cardiac murmur but of not of cardiac origin.

A localized systolic or continuous bruit may be heard in hyperthyroidism from Graves disease or toxic multinodular goiter.

For palpable solitary nodules, ultrasound and possible fine-needle aspiration are advised. Ultrasound usually reveals multiple additional nonpalpable nodules; only 5% of nodules are malignant.^{5,6}

Carotid Arteries and Jugular Veins

Defer a detailed examination of the neck vessels until the cardiovascular examination, when the patient is supine with the head elevated to 30 degrees. For jugular venous distention visible with the patient in the sitting position, assess the heart and lungs promptly. Also, be alert to unusually prominent arterial pulsations. See [Chapter 16](#), Cardiovascular System, pp. 507–513.

Jugular venous distention is a hallmark of heart failure.

RECORDING YOUR FINDINGS

Initially you may use sentences to describe your findings; later you will use phrases. The style in the next box contains phrases appropriate for most write-ups.

Recording the Head, Eyes, Ears, Nose, and Throat (HEENT) Examination

HEENT: Head—The skull is normocephalic/atraumatic (NC/AT). Hair with average texture. **Eyes**—Visual acuity 20/20 bilaterally. Sclera white, conjunctiva pink. Pupils are 4 mm constricting to 2 mm, equally round and reactive to light and accommodations. Disc margins sharp; no hemorrhages or exudates, no arteriolar narrowing. **Ears**—Acuity good to whispered voice. Tympanic membranes (TMs) with good cone of light. Weber midline. AC > BC. **Nose**—Nasal mucosa pink, septum midline; no sinus tenderness. **Throat (or mouth)**—Oral mucosa pink, dentition good, pharynx without exudates.

Neck—Trachea midline. Neck supple; thyroid isthmus palpable, lobes not felt.

Lymph Nodes—No cervical, axillary, epitrochlear, inguinal adenopathy.

OR

HEENT: Head—The skull is normocephalic/atraumatic. Frontal balding. **Eyes**—Visual acuity 20/100 bilaterally. Sclera white; conjunctiva injected. Pupils constrict 3 mm to 2 mm, equally round and reactive to light and accommodation. Disc margins sharp; no hemorrhages or exudates. Arteriolar-to-venous ratio (AV ratio) 2:4; no AV nicking. **Ears**—Acuity diminished to whispered voice; intact to spoken voice. TMs clear. **Nose**—Mucosa swollen with erythema and clear drainage. Septum midline. Tender over maxillary sinuses. **Throat**—Oral mucosa pink, dental caries in lower molars, pharynx erythematous, no exudates.

Neck—Trachea midline. Neck supple; thyroid isthmus midline, lobes palpable but not enlarged.

Lymph Nodes—Submandibular and anterior cervical lymph nodes tender, 1 cm × 1 cm, rubbery and mobile; no posterior cervical, epitrochlear, axillary, or inguinal lymphadenopathy.

HEALTH PROMOTION AND COUNSELING: EVIDENCE AND RECOMMENDATIONS

Important Topics for Health Promotion and Counseling

- Screening for thyroid dysfunction
- Thyroid cancer screening

Screening for Thyroid Dysfunction

Epidemiology.

Thyroid dysfunction is characterized as either underactive (hypothyroidism) or overactive (hyperthyroidism) and can be either subclinical or overt. Dysfunction can be defined biochemically based on levels of thyroid-stimulating hormone (TSH) and thyroid hormones (thyroxine [T₄], triiodothyronine [T₃]). Subclinical hypothyroidism is associated with increased risk for cardiovascular disease, whereas subclinical hyperthyroidism is associated with cardiovascular mortality, atrial fibrillation, and decreased bone density. The prevalence of subclinical thyroid disease in the United States is estimated to be about 5% among women and 3% among men.⁷ Only a small proportion of these persons are likely to progress to overt thyroid disease, and the population prevalence of undiagnosed overt thyroid disease is about 0.5%. Risk factors for hypothyroidism include autoimmune thyroiditis, older age, Caucasian race, type 1 diabetes, Down syndrome, goiter, external beam radiation to the head and neck area, and family history. Risk factors for hyperthyroidism include

female gender, older age, African ancestry, low iodine intake, family history, and medications (amiodarone).

Screening.

The U.S. Preventive Services Task Force (USPSTF) found no studies addressing the benefits and harms of screening with any thyroid tests for either subclinical or undiagnosed overt thyroid dysfunction.⁷ The Task Force did find evidence that treating subclinical hypothyroidism was associated with a decreased risk for coronary disease events. However, they concluded that evidence was insufficient to recommend for or against screening asymptomatic nonpregnant adults (grade I).⁸ The American Association of Clinical Endocrinologists/American Thyroid Association guideline advises an aggressive case-finding approach for patients with risk factors and nonspecific symptoms potentially suggestive of thyroid dysfunction.⁹

Screening for Thyroid Cancer

Epidemiology.

The incidence rate of thyroid cancer in the United States has more than tripled over the past four decades, and nearly 54,000 cases were expected to be diagnosed in 2018.^{10,11} However, thyroid cancer mortality rates have remained relatively stable during this time, and only about 2,000 deaths were expected in 2018. The overall 5-year survival rate for thyroid cancer is 98.2%, ranging from 99.9% for early-stage cancers to 56.4% for cancers diagnosed at advanced stage. More than two thirds of thyroid cancers are diagnosed at an early stage. Risk factors for thyroid cancer include head and neck radiation exposure; having a first-degree relative diagnosed with thyroid cancer; and hereditary conditions such as multiple endocrine neoplasia syndrome type 2 or familial medullary thyroid cancer.¹² Women are three times as likely to be diagnosed with thyroid cancer as men.

Screening.

The head and neck examination section describes palpating the thyroid gland to characterize glandular tissue and to identify nodules. Nodules are common findings and are usually benign; however, nodules that are ≥ 2 cm, firm, and fixed to adjacent tissues are concerning for malignancy.¹³ Ultrasound imaging is recommended to further evaluate thyroid nodules to determine whether

biopsy is indicated. While neck palpation and ultrasound could potentially be used as thyroid cancer screening tests, the USPSTF has recommended against screening for thyroid cancer (grade D).¹⁴ The Task Force found inadequate evidence that screening was beneficial but concluded that potential harms, related to overdiagnosis and overtreatment, were at least moderate.

Table 11-1. Symptoms and Signs of Thyroid Dysfunction

	Hyperthyroidism	Hypothyroidism
Symptoms	Nervousness Weight loss despite increased appetite Excessive sweating and heat intolerance Palpitations Frequent bowel movements Tremor and proximal muscle weakness	Fatigue, lethargy Modest weight gain with anorexia Dry, coarse skin and cold intolerance Swelling of face, hands, and legs Constipation Weakness, muscle cramps, arthralgias, paresthesias, impaired memory, and hearing
Signs	Warm, smooth, moist skin With Graves disease, eye signs such as stare, lid lag, and exophthalmos Increased systolic and decreased diastolic blood pressures Tachycardia or atrial fibrillation Hyperdynamic cardiac pulsations with an accentuated S ₁ Tremor and proximal muscle weakness	Dry, coarse, cool skin, sometimes yellowish from carotene, with nonpitting myxedema and loss of hair Periorbital myxedema Low-pitched speech Decreased systolic and increased diastolic blood pressures Bradycardia and, in late stages, hypothermia Sometimes decreased intensity of heart sounds Prolonged relaxation phase during ankle reflex Impaired memory, mixed hearing loss, somnolence, peripheral neuropathy, carpal tunnel syndrome

Sources: Siminoski K. *JAMA*. 1995;273:813; McDermott MT. *Ann Intern Med*. 2009;151:ITC6–1; McDermott MT. *Ann Intern Med*. 2012;157:ITC1–1; Franklyn JA. *Ann Endocrinol*. 2007;68:229.

Table 11-2. Selected Facies

FACIAL SWELLING



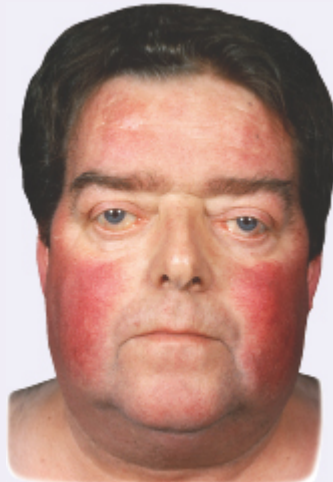

Cushing Syndrome

The increased adrenal cortisol production of Cushing syndrome produces a round or “moon” face with red cheeks. Excessive hair growth may be present in the mustache, sideburn areas, and chin (as well as the chest, abdomen, and thighs).



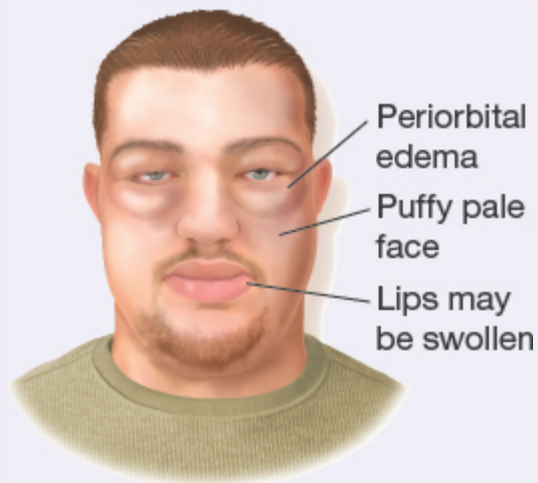

Nephrotic Syndrome

Glomerular disease causes excess albumin excretion, which reduces intravascular colloid osmotic pressure, causing hypovolemia, then sodium and water retention. The face becomes edematous and often pale. Swelling usually appears first around the eyes and in the morning. When severe, the eyes appear slit like.



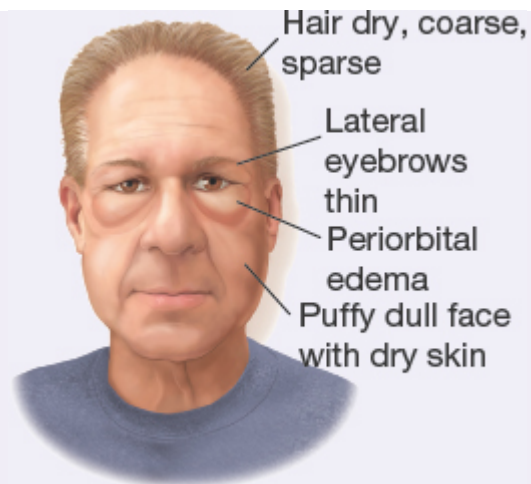

Myxedema

In severe hypothyroidism (myxedema) mucopolysaccharide deposition in the dermis leads to a dull, puffy facies. The edema, often pronounced around the eyes, does not pit with pressure. The hair and eyebrows are dry, coarse, and thinned, classically with loss of the lateral third of the eyebrows. The skin is dry.

OTHER FACIES



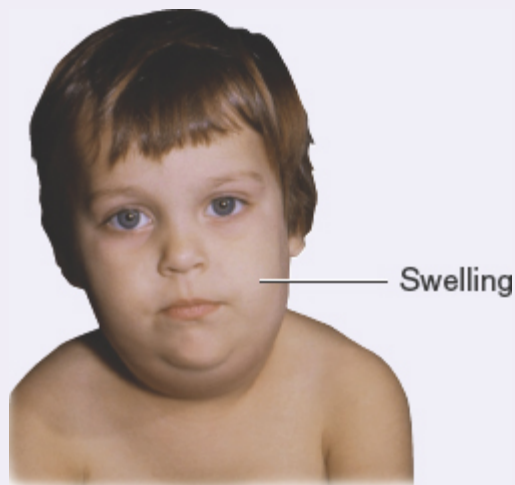

Parotid Gland Enlargement

Chronic bilateral asymptomatic parotid gland enlargement may be associated with obesity, diabetes, cirrhosis, and other conditions. Note the swellings anterior to the ear lobes and above the angles of the jaw. Gradual unilateral enlargement suggests neoplasm. Acute enlargement is seen in mumps.



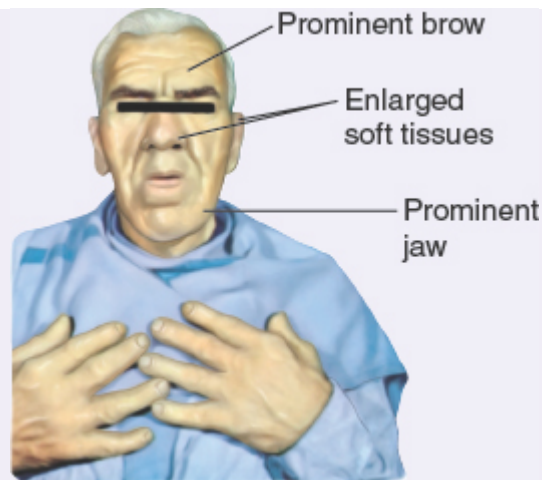

Acromegaly

The increased growth hormone of acromegaly produces enlargement of both bone and soft tissues. The head is elongated, with bony prominence of the forehead, nose, and lower jaw. Soft tissues of the nose, lips, and ears also enlarge. The facial features appear generally coarsened.

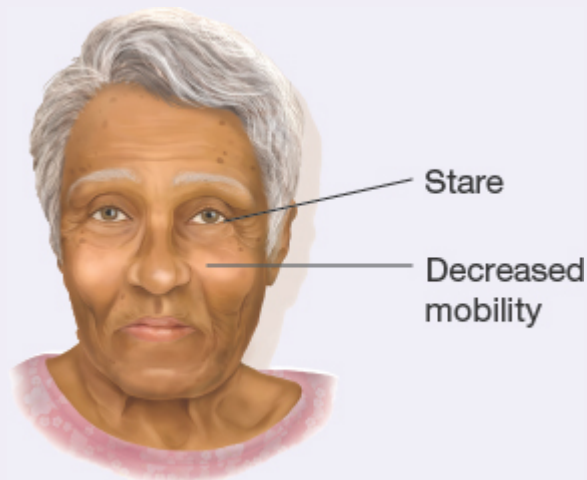

Parkinson Disease

In this neurodegenerative disorder linked to loss of the neurotransmitter dopamine, there is decreased facial mobility and masklike facies, with decreased blinking and a characteristic stare. Since the neck and upper trunk tend to flex forward, the patient seems to peer upward toward the observer. Facial skin becomes oily, and drooling may occur.

Source of photo: **Cushing Syndrome**—Courtesy of Getty Images.

Table 11-3. Thyroid Enlargement and Function



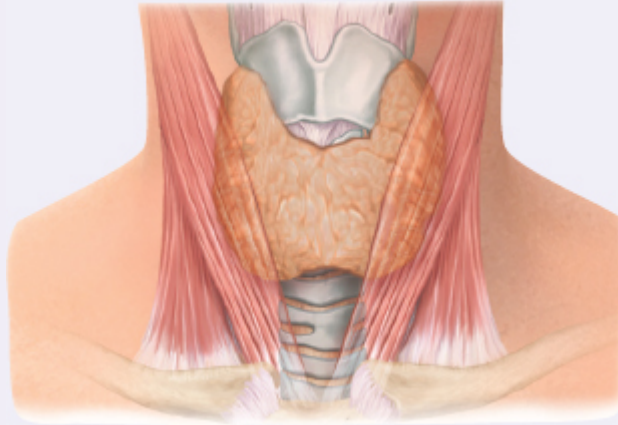

Diffuse Enlargement. Includes the isthmus and lateral lobes; there are no discretely palpable nodules. Causes include Graves disease, Hashimoto thyroiditis, and endemic goiter.



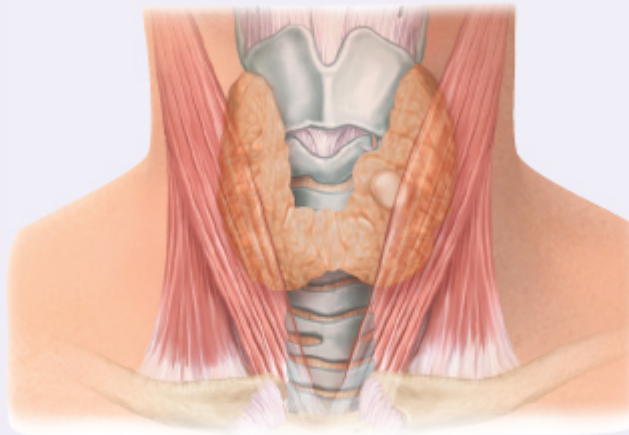

Single Nodule. May be a cyst, a benign tumor, or one nodule within a multinodular gland. It raises the question of malignancy. Risk factors are prior irradiation, hardness, rapid growth, fixation to surrounding tissues, enlarged cervical nodes, and occurrence in men.



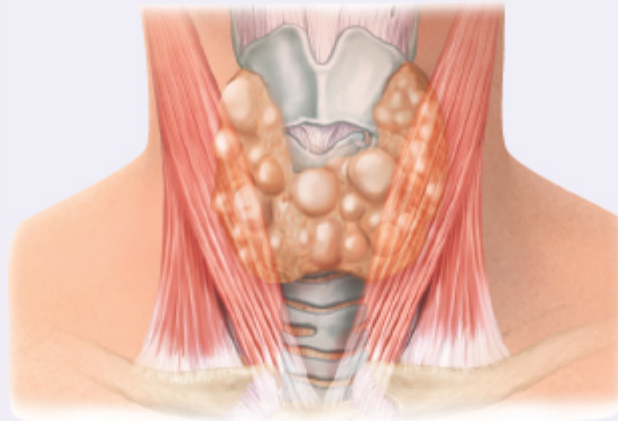

Multinodular Goiter. An enlarged thyroid gland with two or more nodules suggests a metabolic rather than a neoplastic process. Positive family history and continuing nodular enlargement are additional risk factors for malignancy.

REFERENCES

1. Robbins KT, Clayman G, Levine PA, et al. Neck dissection classification update revisions proposed by the American Head and Neck Society and the American Academy of Otolaryngology—Head and Neck Surgery. *Arch Otolaryngol Head Neck Surg.* 2002;128(7):751–758.
2. Bitner MD, Capes JP, Houry DE. Images in emergency medicine. Adult epiglottitis. *Ann Emerg Med.* 2007;49(5):560, 563.
3. White ML, Doherty GM, Gauger PG. Evidence-based surgical management of substernal goiter. *World J Surg.* 2008;32(7):1285–1300.
4. De Filippis EA, Sabet A, Sun MR, et al. Pemberton’s sign: explained nearly 70 years later. *J Clin Endocrinol Metab.* 2014;99(6):1949–1954.
5. Durante C, Costante G, Lucisano G, et al. The natural history of benign thyroid nodules. *JAMA.* 2015;313(9):926–935.
6. Popoveniuc G, Jonklaas J. Thyroid nodules. *Med Clin North Am.* 2012;96(2):329–349.
7. Rugge JB, Bougatsos C, Chou R. Screening and treatment of thyroid dysfunction: an evidence review for the U.S. Preventive Services Task Force. *Ann Intern Med.* 2015;162(1):35–45.
8. LeFevre ML; US Preventive Service Task Force. Screening for thyroid dysfunction: U.S. Preventive Services Task Force recommendation statement. *Ann Intern Med.* 2015;162(9):641–650.
9. Hennessey JV, Garber JR, Woeber KA, et al. American Association of Clinical Endocrinologists and American College of Endocrinology Position Statement on Thyroid Dysfunction Case Finding. *Endocr Pract.* 2016;22(2):262–270.
10. Howlader N, Noone AM, Krapcho M, et al. SEER Cancer Statistics Review, 1975–2014. 2017; https://seer.cancer.gov/csr/1975_2014/.
11. Siegel RL, Miller KD, Jemal A. Cancer statistics, 2018. *CA Cancer J Clin.* 2018;68(1):7–30.
12. American Cancer Society. Thyroid cancer risk factors. <https://www.cancer.org/cancer/thyroid-cancer/causes-risks-prevention/risk-factors.html>. Accessed April 16, 2018.
13. Bomeili SR, LeBeau SO, Ferris RL. Evaluation of a thyroid nodule. *Otolaryngol Clin North Am.* 2010;43(2):229–238.
14. U.S. Preventive Service Task Force, Bibbins-Domingo K, Grossman DC, et al. Screening for thyroid cancer: US Preventive Services Task Force recommendation statement. *JAMA.* 2017;317(18):1882–1887.

CHAPTER 12

Eyes

The Bates' suite offers these additional resources to enhance learning and facilitate understanding of this chapter:

- *Bates' Pocket Guide to Physical Examination and History Taking*, 9th edition
- *Bates' Visual Guide to Physical Examination* (Vol. 7: Head, Eyes, and Ears)
- thePoint online resources, for students and instructors:
<http://thepoint.lww.com>

ANATOMY AND PHYSIOLOGY

The eye sits in the quadrilateral-shaped bony socket called the *orbit*. In addition to protecting its contents, the orbit supports and ensures that the eye's functions are optimized. The extraocular muscles originating from the orbit attach to the relatively tough outer white covering of the eyeball called the *sclera* (white of the eye). This external covering of the eye is continuous with the dura of the central nervous system (Fig. 12-1).

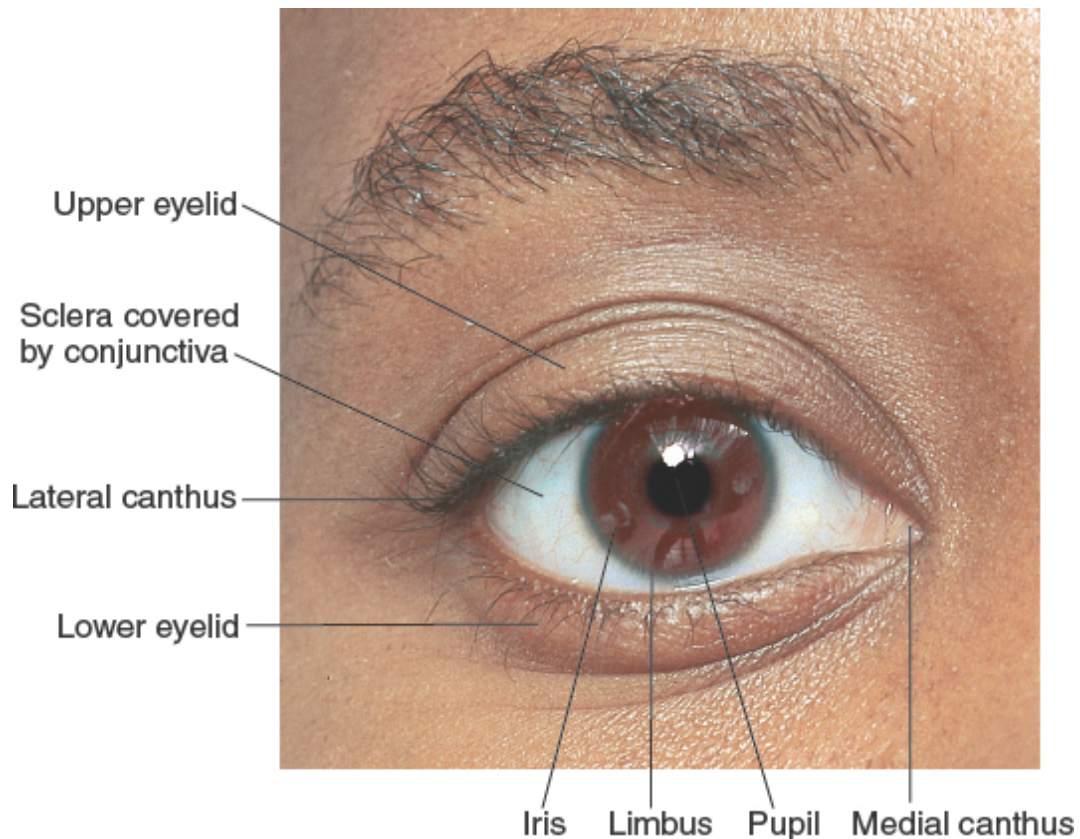

FIGURE 12-1. Surface anatomy of the eye and eyelids.

The colored circular muscle, the *iris*, gives us our eye color. The muscles of the iris dilate and constrict to control the amount of light allowed to enter the eye through its central aperture, the *pupil*. A transparent external surface, the *cornea*, covers both the pupil and the iris and is continuous with the sclera. Identify the structures illustrated in [Figure 12-2](#). Note that the upper eyelid covers a portion of the iris but does not normally overlay the pupil. The opening between the eyelids is called the *palpebral fissure*.

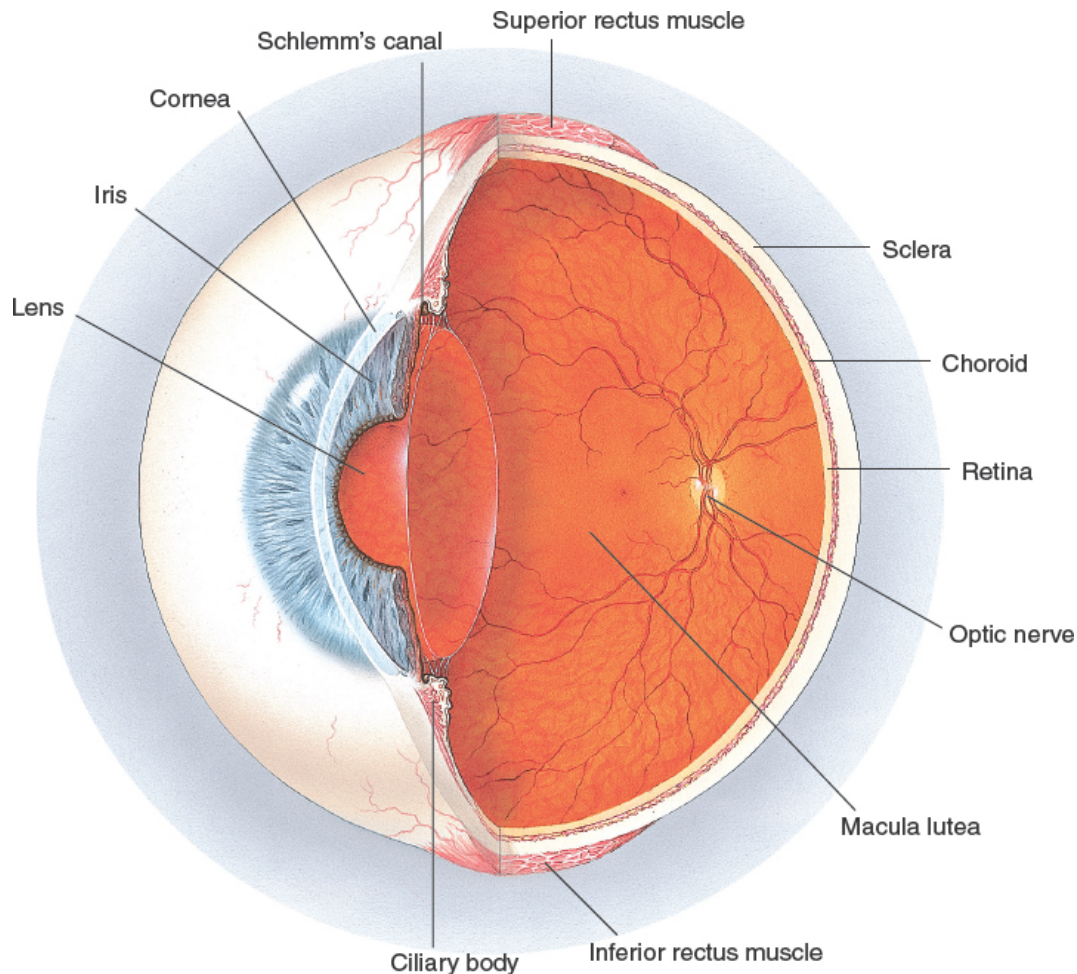

FIGURE 12-2. The normal eye, whole and cutaway views.

The surface of the eye and the inner surfaces of the eyelids are covered with a thin, transparent membrane called the *conjunctiva*. The conjunctiva is a clear but highly vascularized mucous membrane with two components. The *bulbar conjunctiva* covers most of the anterior eyeball, adhering loosely to the underlying tissue. It meets the cornea at the *limbus*. The *palpebral conjunctiva* lines the eyelids. The two parts of the conjunctiva merge in a folded *fornix* that permits movement of the eyeball. The conjunctiva functions to lubricate and protect the eye.

The conjunctivae are usually transparent but can swell and become injected (“bloodshot”) during times of infection, inflammation, or injury.

Along the eyelid margins lie firm strips of connective tissue called *tarsal plates* (Fig. 12-3). Each plate contains parallel rows of *meibomian glands*

(also known as *tarsal glands*), which open on the lid margin and provide oily lubrication to the ocular surface. The *levator palpebrae superioris*, the primary muscle that raises the upper eyelid, is innervated by the *oculomotor nerve*, cranial nerve (CN) III. *Müller's muscle* is a smooth muscle innervated by the sympathetic nervous system, which also contributes to lid elevation.

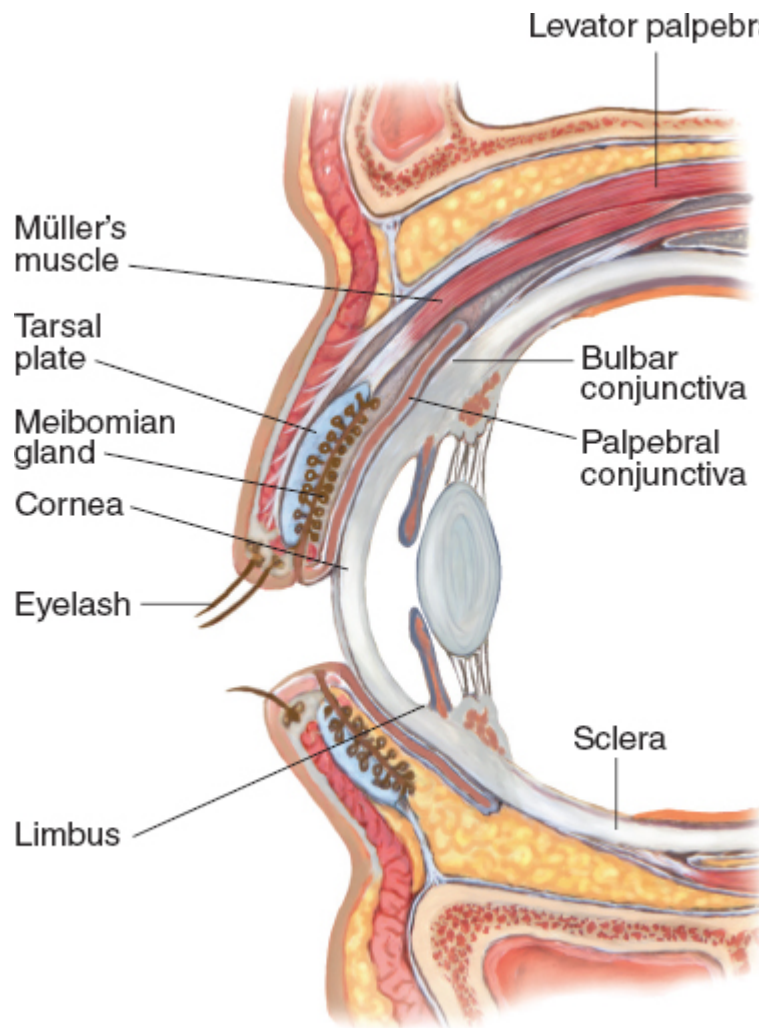

FIGURE 12-3. Sagittal section of the anterior eye.

The *tear film* protects the conjunctiva and cornea from drying, inhibits microbial growth, and gives a smooth optical surface to the cornea. This fluid consists of three layers: an *oily layer* from the meibomian glands, an *aqueous layer* from the lacrimal glands, and a *mucinous layer* from the conjunctival glands. The *lacrimal gland* lies in the superolateral orbit ([Fig. 12-4](#)). The tear fluid spreads across the eye and drains medially through

two tiny holes on the superior and inferior medial eyelid margin called *lacrimal puncta*. The tears then pass through the canaliculi into the *lacrimal sac* and on into the nose through the *nasolacrimal duct*.

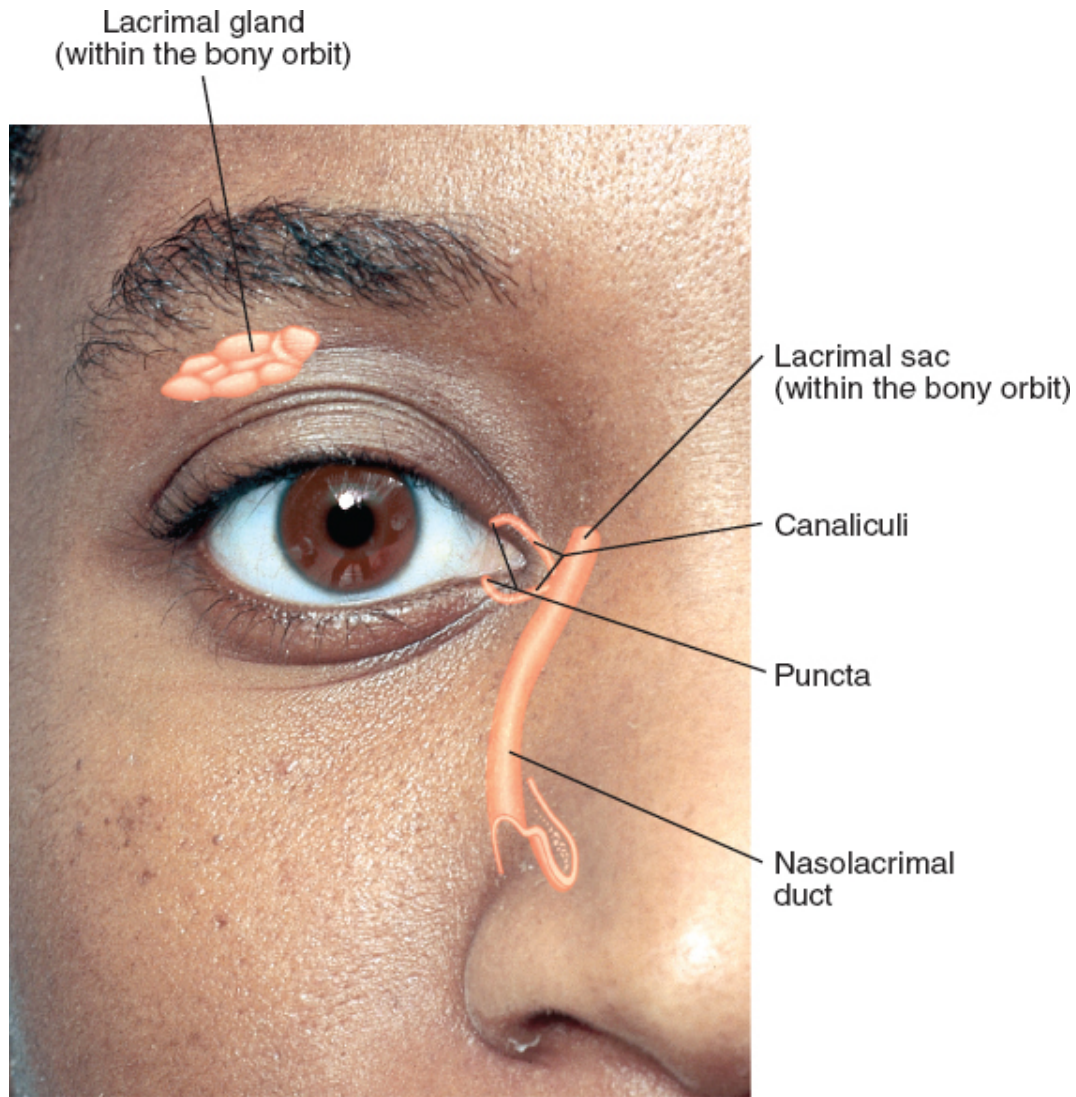

FIGURE 12-4. Lacrimal apparatus and drainage system.

Located behind the iris is a transparent structure, the *lens*, suspended by ligaments (*zonule fibers*). The contraction or relaxation of these ligaments by muscles of the ciliary body control the thickness of the lens, allowing the eye to adjust focus on near or distant objects (*accommodation*) and project a clear image into the *retina*, the sensory part of the eye.

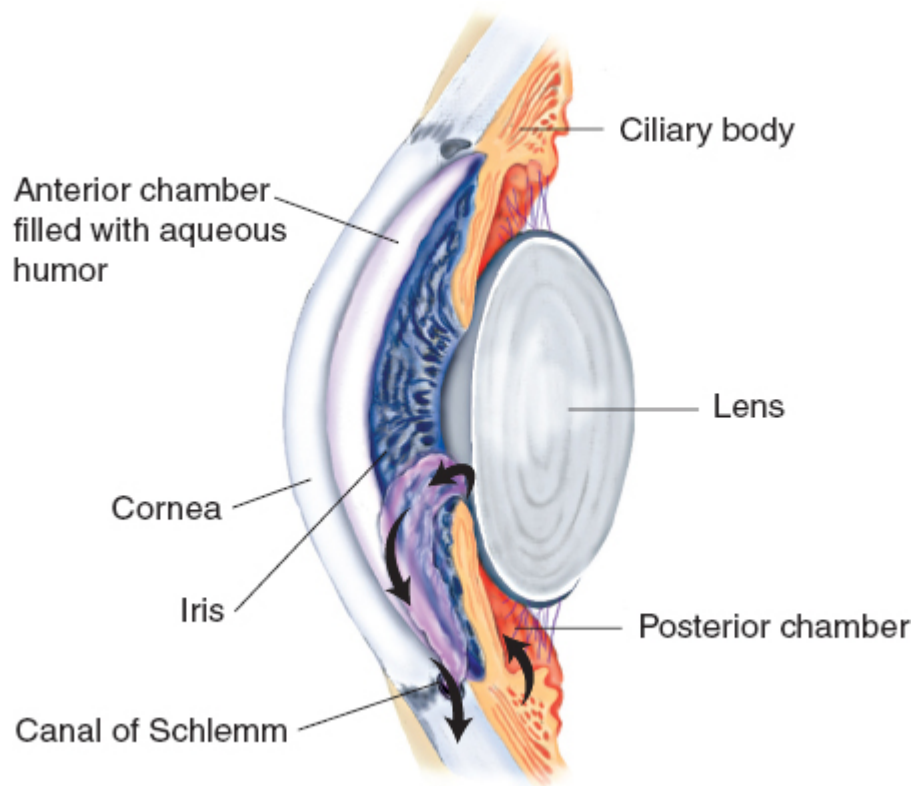

FIGURE 12-5. Circulation of aqueous humor.

There are three chambers of fluid in the eye. The *anterior chamber* (between the cornea and iris) and the *posterior chamber* (between the iris and the lens) are filled with a clear liquid called *aqueous humor*. The third, the *vitreous chamber* (between the lens and the retina), is filled with a more viscous and gelatinous fluid, the *vitreous humor*, which helps maintain the shape of the eye. Aqueous humor is produced by the ciliary body, circulates from the posterior chamber through the pupil into the anterior chamber, and drains out through the *canal of Schlemm*. This circulatory system helps to maintain and control the intraocular pressure (Fig. 12-5).

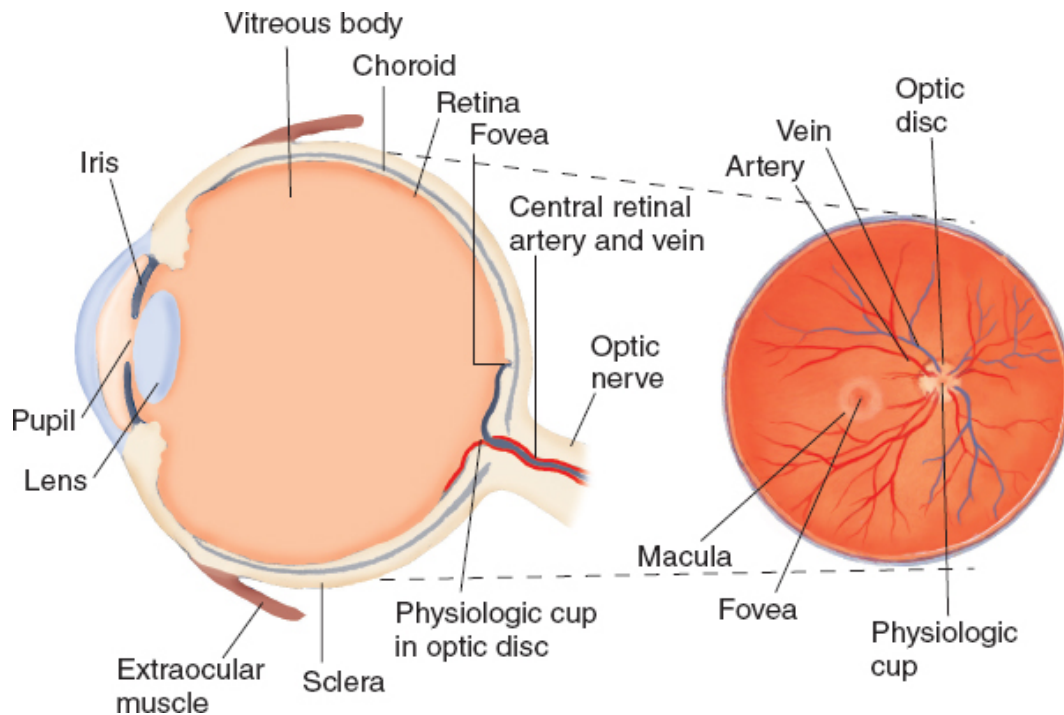

FIGURE 12-6. Cross-section of right eye showing the fundus as seen with an ophthalmoscope.

The posterior portion of the eye that is seen through the ophthalmoscope is commonly called the *optic fundus* (Fig. 12-6). Structures here include the retina, choroid, vitreous, retinal vessels, macula, fovea, and optic disc. The *optic disc*, an important structure visible with an ophthalmoscope, denotes the entry point of the optic nerve. Lateral and slightly inferior to the disc is a small depression in the retinal surface that marks the point of central vision. Around it is a darkened circular area called the *fovea*. The roughly circular *macula* surrounds the fovea and lies within the flanking retinal vessels.

Visual Fields

A *visual field* is the entire area seen by an eye when it looks at a central point. Fields are conventionally diagrammed on circles from the patient's point of view looking "through" the piece of paper. The cross represents the focus of gaze, which can be divided into quadrants. Note that the fields extend farthest on the temporal sides. Visual fields are normally limited by the brows above, the cheeks below, and the nose medially. A lack of retinal receptors at the optic disc produces an oval *blind spot* in the normal field of each eye, 15 degrees temporal to the line of gaze.

When a person is using both eyes, the two visual fields overlap in an area of binocular vision—this phenomenon allows for *stereopsis*, or *3D depth perception* (Fig. 12-7).

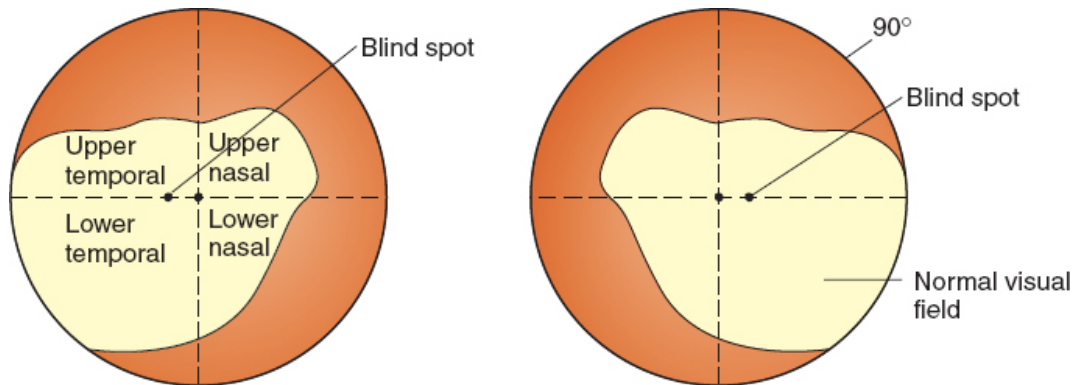

FIGURE 12-7. Visual field of left and right eyes.

Visual Pathways

To see an image, light reflected from the target must pass through the pupil and be focused on photoreceptors in the retina. Nerve impulses, stimulated by light, are conducted from the retina through the *optic nerve* (CN II), *optic tract* on each side, then on to a curving tract called the *optic radiation*. This ends in the *visual cortex*, a part of the occipital lobe.

Pupillary Reactions.

Pupillary size changes in response to light and to the effort of focusing on a near object.

Light Reaction. A light beam shining onto one retina causes pupillary constriction in that eye, termed the *direct* reaction to light, and in the contralateral eye, the *consensual* reaction to light. The initial sensory pathways are similar to those described for vision: retina, optic nerve (CN II), and optic tract, which diverges in the midbrain. The motor impulses back to the constrictor muscles of the iris of each eye are transmitted through both oculomotor nerves (CN III) (Fig. 12-8).

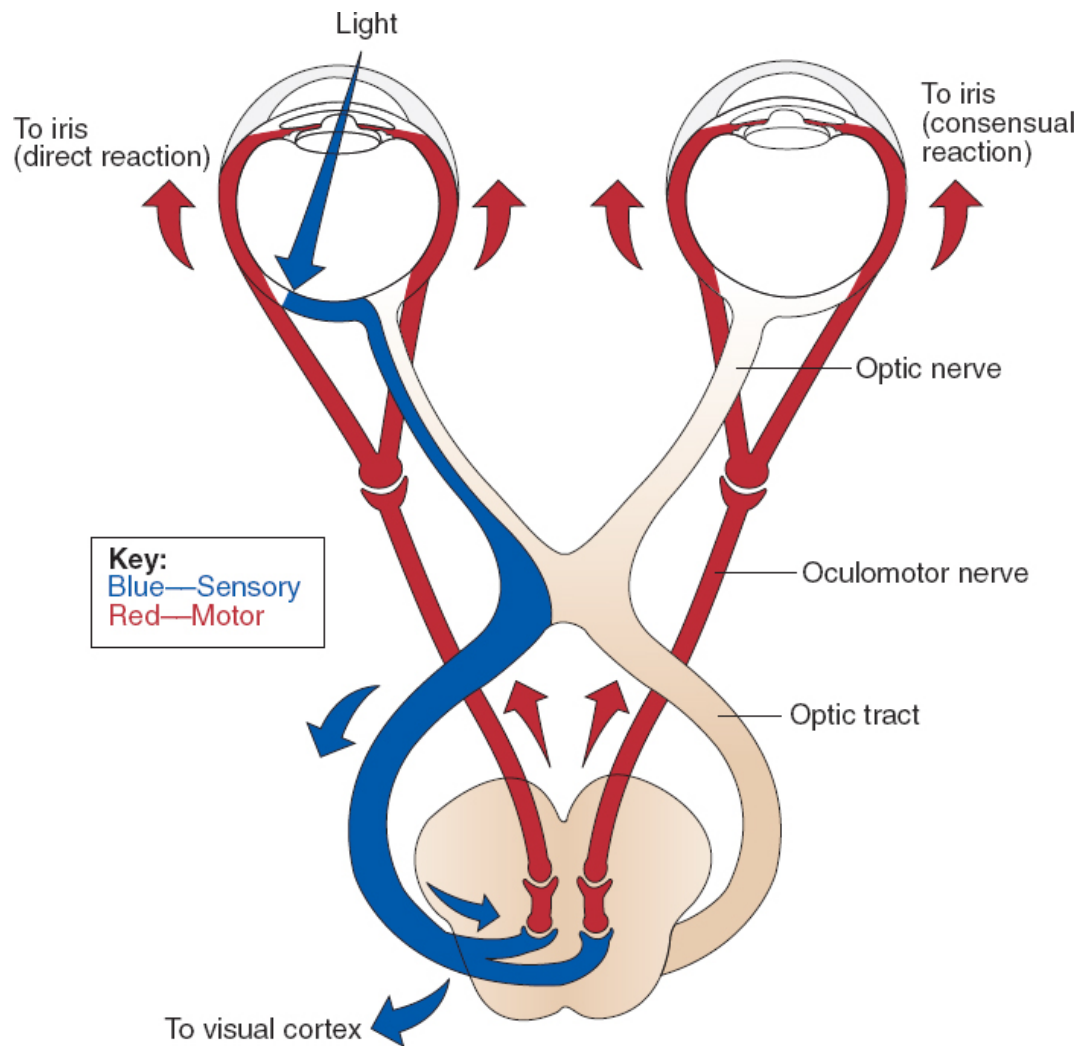

FIGURE 12-8. Pathways of the light reaction.

Near Reaction. When a person shifts gaze from a far object to a near object, the pupils constrict (Fig. 12-9). This response, like the light reaction, is mediated by the oculomotor nerve (CN III). Coincident with this pupillary constriction, but not part of it, are (1) convergence of the eyes, a bilateral medial rectus movement; and (2) accommodation, an increased convexity of the lenses caused by contraction of the ciliary muscles. In accommodation, the change in shape of the lenses brings near objects into focus; physically, this takes place behind the iris and is not visible to the examiner.

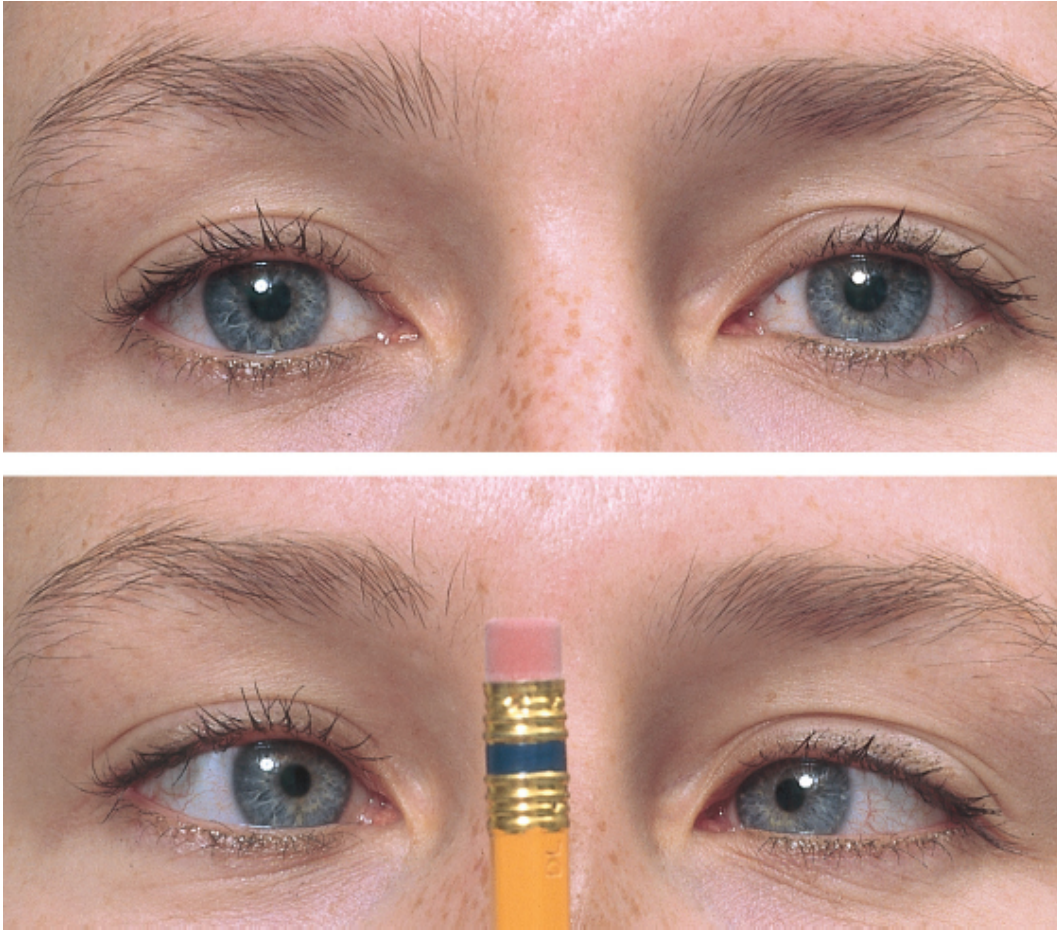

FIGURE 12-9. The pupils constrict when the focus shifts to a close object.

Autonomic Nerve Supply to the Eyes

Fibers traveling in the oculomotor nerve (CN III) and producing pupillary constriction are part of the parasympathetic nervous system, as shown in [Box 12-1](#). The iris is also supplied by sympathetic fibers. When these are stimulated, the pupil dilates, and the upper eyelid will rise due to stimulation of Müller's muscle. The sympathetic pathway takes a complicated path, which starts in the hypothalamus and passes down through the brainstem and cervical cord into the neck. The neurons travel with the brachial plexus at the lung apex before returning back to the superior cervical ganglion near the mandible. From there, it follows the carotid artery or its branches into the orbit.

A lesion anywhere along this pathway may impair sympathetic effects that dilate the pupil and will cause **miosis**.

Box 12-1. Autonomic Stimulation

- Parasympathetics: Pupillary constriction
- Sympathetics: Pupillary dilation and raising of upper eyelid (Müller's muscle)

Extraocular Movements

The extraocular muscles that are responsible for eye movements are the *lateral* and *medial recti*, the *superior* and *inferior recti*, and the *superior* and *inferior obliques* (Box 12-2). You can test the function of each muscle and its CN innervation by asking the patient to move the eye in the direction controlled by that muscle. There are six cardinal directions, indicated by the lines in Figure 12-10.

Box 12-2. Extraocular Muscles and Actions

Extraocular Muscle	Action
Superior rectus	Moves the eye upward (<i>elevation</i>)
Inferior rectus	Moves the eye downward (<i>depression</i>)
Medial rectus	Moves the eye inward toward the nose (<i>adduction</i>)
Lateral rectus	Moves the eye outward away from the nose (<i>abduction</i>)
Superior oblique	Rotates the top of the eye toward the nose around the long axis (<i>intorsion</i>) Also moves the eye downward (<i>depression</i>)
Inferior oblique	Rotates the top of the eye away from the nose around the long axis (<i>extorsion</i>) Also moves the eye upward (<i>elevation</i>)

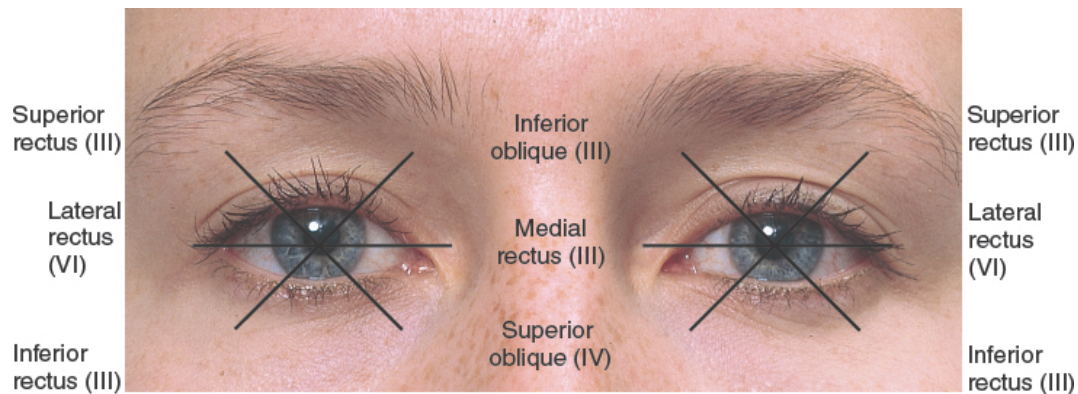

FIGURE 12-10. Cardinal directions of gaze, extraocular muscles, and their CN innervation.

In each position of gaze, a muscle of one eye is coupled (*yoked*) with a muscle of the other eye for conjugate gaze in a certain direction. If one of these muscles is paralyzed, the eye will deviate from its normal position in that direction of gaze, and the eyes will no longer appear conjugate, or parallel.

The extraocular muscles are innervated by three cranial nerves: the abducens, the trochlear, and the oculomotor. The *abducens nerve* (CN VI) innervates the lateral rectus muscle. The *trochlear nerve* (CN IV) supplies the superior oblique muscle. The *oculomotor nerve* (CN III) supplies all the rest of the extraocular muscles.

Nerve damage or injury to the muscle, due to head trauma, congenital causes, or central lesions, can cause aberrations in this yoked system and lead to *diplopia* (double vision).

HEALTH HISTORY: GENERAL APPROACH

The eyes are considered to be the “windows to the soul.” Not only does our visual system allow us to interpret and interact with the outside world, but the eyes and vision can reflect the state of our current health. Careful interpretation of a thorough ocular history helps generate a comprehensive differential diagnosis. Furthermore, clues from the eye examination may prompt a more comprehensive neurologic examination or further diagnostic work-up. Careful attention to the health interview and physical examination,

with a focus on features and findings that do not fit a typical benign pattern, can often distinguish a common condition from a serious underlying disease.

Start with general questions about vision and ocular function: “How is your vision?” and “How are your eyes?” Make sure to ask whether the symptoms involve one eye or both as well as the onset and duration of any symptoms. You can then hone in on the area involved with specific questions. Make sure to ask about inflammatory signs, such as pain, swelling, erythema, warmth, and/or loss of function.

In addition to previous medical history, always remember to ask about previous ocular history, including questions about surgery, eye drops, and use of glasses. When asking about eye medications, ask about over-the-counter medications, vitamins, or supplements. Family ocular history can be relevant as well.

Common or Concerning Symptoms

- Change in vision: blurred vision, loss of vision, floaters, flashing lights
- Eye pain, redness, or tearing
- Double vision (*diplopia*)

Vision Changes

Begin with open-ended questions such as “Have you had any trouble with your eyes?” If the patient reports a change in vision, pursue the related details.

- Is vision worse during close work or at distances?

Difficulty with close work suggests **hyperopia** (farsightedness) or **presbyopia** (aging vision), and, difficulty with distance vision, suggest **myopia** (nearsightedness).

- Is there blurred vision? If yes, is the onset sudden or gradual? If sudden and unilateral, is the visual loss painless or painful? Is it associated with

headache?

If sudden visual loss is unilateral and painless, consider vitreous hemorrhage from diabetes or trauma, macular degeneration, retinal detachment, retinal vein occlusion, or central retinal artery occlusion.

If painful, causes are usually in the cornea and anterior chamber such as corneal ulcer, uveitis, traumatic **hyphema**, and acute angle closure glaucoma.¹⁻³ Optic neuritis from multiple sclerosis may also be painful.⁴ Immediate referral is warranted.^{5,6} If associated with headache, a thorough neurologic examination is warranted.

- Is the visual loss unilateral? If so, is it painful or painless?

If it is associated with headache, jaw pain or claudication, it may be associated with giant-cell arteritis. If painless, it may be associated with a vascular occlusion, retinal detachment, or hemorrhage.

- Is the visual loss bilateral? (Sudden bilateral visual loss is rare.) If so, is it painful?

If bilateral and painless, consider vascular etiologies, stroke, or non-physiologic causes. If bilateral and painful, consider intoxication, trauma, chemical or radiation exposures.

- Is the onset of bilateral visual loss gradual?

Gradual vision loss usually arises from **cataracts**, glaucoma, or macular degeneration.

- Location of visual loss may also be helpful. Is there blurring of the entire field of vision or only parts of it?

Slow central loss may occur with nuclear cataract (p. 387) and macular degeneration⁷ (p. 377). Peripheral loss can be seen in advanced open-angle glaucoma (p. 381) with unilateral loss with hemianopsia and quadrantic defects (p. 384). Though they may

be asymmetric, these conditions are often bilateral disease processes.

- If the visual field defect is partial, is it central, peripheral, or on only one side?
- Is the visual field defect bilateral? Are there any patterns that we can help localize the lesion?
- Are there specks in the vision or areas where the patient cannot see (scotomas)? If so, do they move around in the visual field with shifts in gaze or are they fixed?

Moving specks or strands suggest vitreous floaters; fixed defects, or *scotomas*, suggest lesions in the retina, visual pathway, or brain.

- Are there lights flashing across the field of vision?

Vitreous floaters may accompany this symptom.

Flashing lights with new vitreous floaters suggest traction on the retina with detachment of the vitreous body from the retina. Prompt consultation is indicated to rule out retinal tears or detachments.⁸

- Does the patient wear glasses? Contact lenses? Has the patient undergone refractive surgery?

Eye Pain, Redness, or Tearing

Ask about pain in or around the eyes, redness, and excessive tearing or watering.

A red painless eye is seen in **subconjunctival hemorrhage** and **episcleritis**. A red eye with a gritty sensation is seen in viral conjunctivitis and dry eye. A red painful eye is seen in corneal abrasions, foreign bodies, **corneal ulcers**, acute angle closure glaucoma, herpes keratitis, fungal keratitis, hyphema, and uveitis.^{9,10} See Table 12-1, Red Eyes, pp. 382–383.

Double Vision

Check for double vision, or *diplopia*. If present, find out if the images are side by side (*horizontal diplopia*) or on top of each other (*vertical diplopia*). Does diplopia persist with one eye closed? Which eye is affected?

Diplopia is seen in lesions in the brainstem or cerebellum and with weakness or paralysis of one or more extraocular muscles, as in horizontal diplopia from palsy of CN III or VI or vertical diplopia from palsy of CN III or IV. Diplopia in one eye, with the other closed, suggests a problem in the ocular surface, cornea, lens, or macula.

One kind of horizontal diplopia is physiologic. Hold one finger upright approximately 6 inches in front of your face, a second at arm's length. When you focus on either finger, the image of the other is double. A patient who notices this phenomenon can be reassured.

PHYSICAL EXAMINATION: GENERAL APPROACH

After the patient interview, a thorough physical examination should follow. Keen observation complements a thoughtful understanding of normal physiology while performing and interpreting the ophthalmologic examination. The eye examination can often provide useful clues to diagnose and monitor systemic diseases. Furthermore, in the nonverbal patient, valuable information regarding the neurologic system, occult intoxications, metabolic derangements, or life-threatening infections can be uncovered. It is important, especially as you begin learning the examination, to follow a systematic approach. Visual acuity is a must in any ophthalmologic examination. Pupillary examination, ocular motility, confrontational visual fields, and color vision should also be tested. The best ophthalmologic examinations require keen observation and detailed reporting. Remember to look at the eye as a whole before focusing on the individual components of the eyeball.

Key Components of the Ophthalmologic Examination

- Test visual acuity using a Snellen eye chart.
- Test visual fields by confrontation.
- Test color vision and contrast sensitivity.
- Assess position and alignment of the eyes (protrusion, deviation).
- Inspect eyebrows (fullness, distribution, scaliness).
- Inspect eyelids and eyelashes (width, edema, color, lesions, eyelid closure).
- Assess the lacrimal apparatus (lumps, swelling, tearing, dryness).
- Inspect the conjunctivae and sclerae (vascular pattern, color, nodules, swelling).
- Inspect the cornea, iris, and lens (opacity, anterior chamber depth).
- Inspect the pupils (size, shape, symmetry).
- Test for pupillary reaction to light (direct and consensual light reactions).
- Inspect the light reflection in the corneas.
- Test the extraocular muscle movements.
- Perform ophthalmoscopic (funduscopy) examination including optic disc and cup, retina, and retinal vessels.

TECHNIQUES OF EXAMINATION

Visual Acuity

Test the acuity of central vision by using a *Snellen eye chart* in a well-lit area, if possible. Position the patient 20 ft from the chart. Patients who wear glasses other than for reading should put them on. Ask the patient to cover one eye with a card (to prevent looking through the fingers) and to read the smallest line of print possible. Coaxing to attempt the next line may improve performance. A patient who cannot read the largest letter can be positioned

closer to the chart; note the intervening distance. Identify the smallest line of print where the patient can identify more than half the letters. Record the visual acuity designated at the side of this line, along with use of glasses, if any. For patients who cannot identify the English alphabet, there are other options to test vision. *Tumbling "E's"* can be used, in which the patient points to the direction of the open face of the letter "E." *Allen cards* display standardized pictures that can be recognized by children over the age of 2 years.

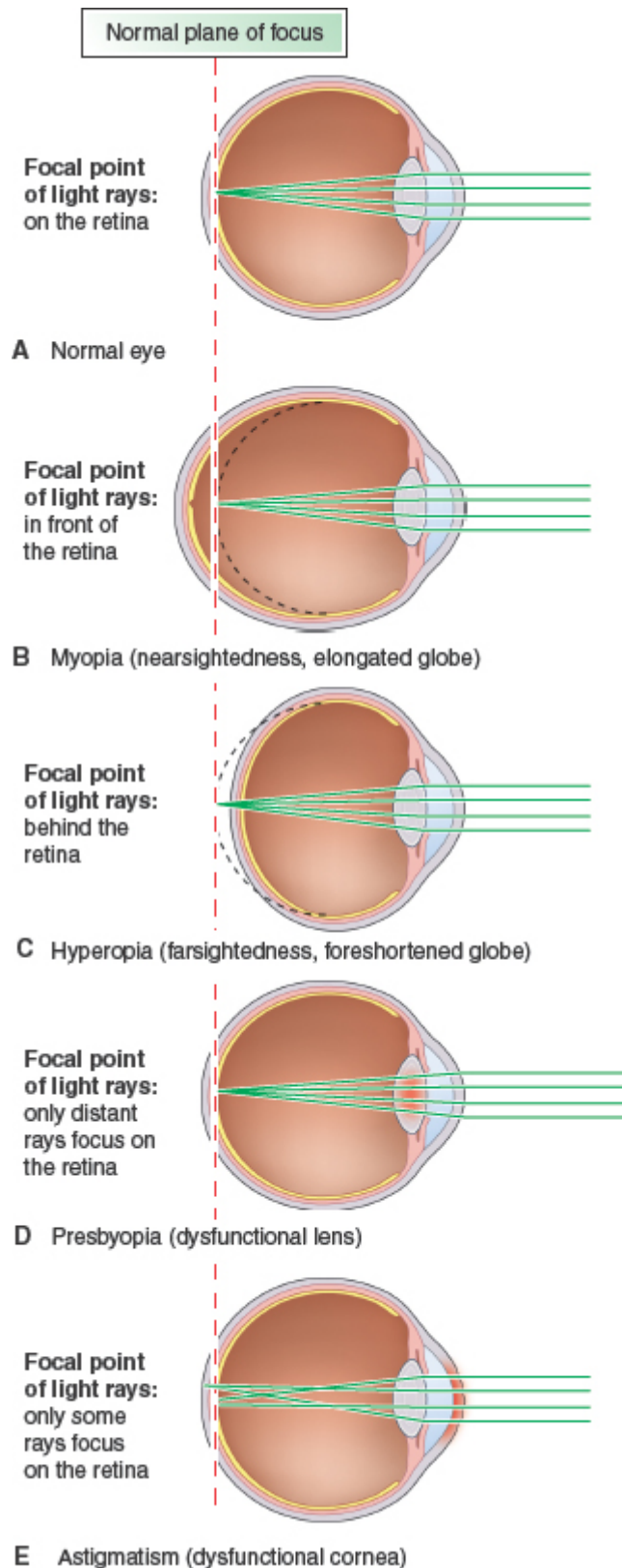

FIGURE 12-11. Refractive disorders. (From McConnell TH. *The Nature of Disease: Pathology for the Health Professions*. 2nd ed. Wolters Kluwer Health/Lippincott

Visual acuity is expressed as two numbers (e.g., 20/30): the first indicates the distance of the patient from the chart, and the second, the distance at which a normal eye can read the line of letters.¹¹ Vision of 20/200 means that, at 20 ft, the patient can read print that a person with normal vision could read at 200 ft. The larger the second number, the worse the vision. “20/40 corrected” means the patient could read the 20/40 line with glasses (a correction).

Myopia (nearsightedness) causes focusing problems for distance vision, whereas *hyperopia* (farsightedness) describes eyesight that is blurry on objects nearby. *Astigmatism* is an imperfection of the cornea or lens causing distortion while looking at near and far objects (Fig. 12-11).

Testing near vision with a handheld card can help identify the need for reading glasses (bifocals or progressive lenses) in patients older than 45 years. You can also use this card to test visual acuity at the bedside. Held 14 inches from the patient’s eyes, the card simulates a Snellen chart.

Presbyopia causes focusing problems for near vision, found in middle-aged and older adults. A person with presbyopia often sees better when the card is farther away.

If you have no charts, screen visual acuity with any available print. If patients cannot read even the largest letters, test their ability to count your raised fingers, detect direction of hand motion, and distinguish light (such as a penlight) from dark.

In the United States, a person is usually considered legally blind when vision in the better eye, corrected by glasses, is 20/200 or less. Legal blindness also results from a constricted field of vision, which is 20 degrees or less in the better eye.

Visual Fields

Confrontation visual field testing is a valuable screening technique for detection of lesions in the anterior and posterior visual pathway.

Nevertheless, even relatively dense quadrantic or hemianopic visual field defects can be missed by confrontation screening tests. A formalized automated perimetry test such as the Humphrey visual field performed by an ophthalmologist is needed to make a definitive diagnosis of a visual field defect.

Refer patients with suspected visual field defects for dedicated ophthalmology evaluation. Causes of anterior pathway defects include glaucoma, optic neuropathy, optic neuritis, and compressive lesions. Posterior pathway defects include stroke and chiasmal tumors.¹²

Static Finger Wiggle Test.

Position yourself about an arm's length away from the patient. Close one eye and have the patient cover the opposite eye while staring at your open eye. So, for example, when the patient covers the left eye, to test the visual field of the patient's right eye, you should cover your right eye to mirror the patient's field of view. Place your hands about 2 ft apart out of the patient's view, roughly lateral to the patient's ears ([Fig. 12-12](#)).



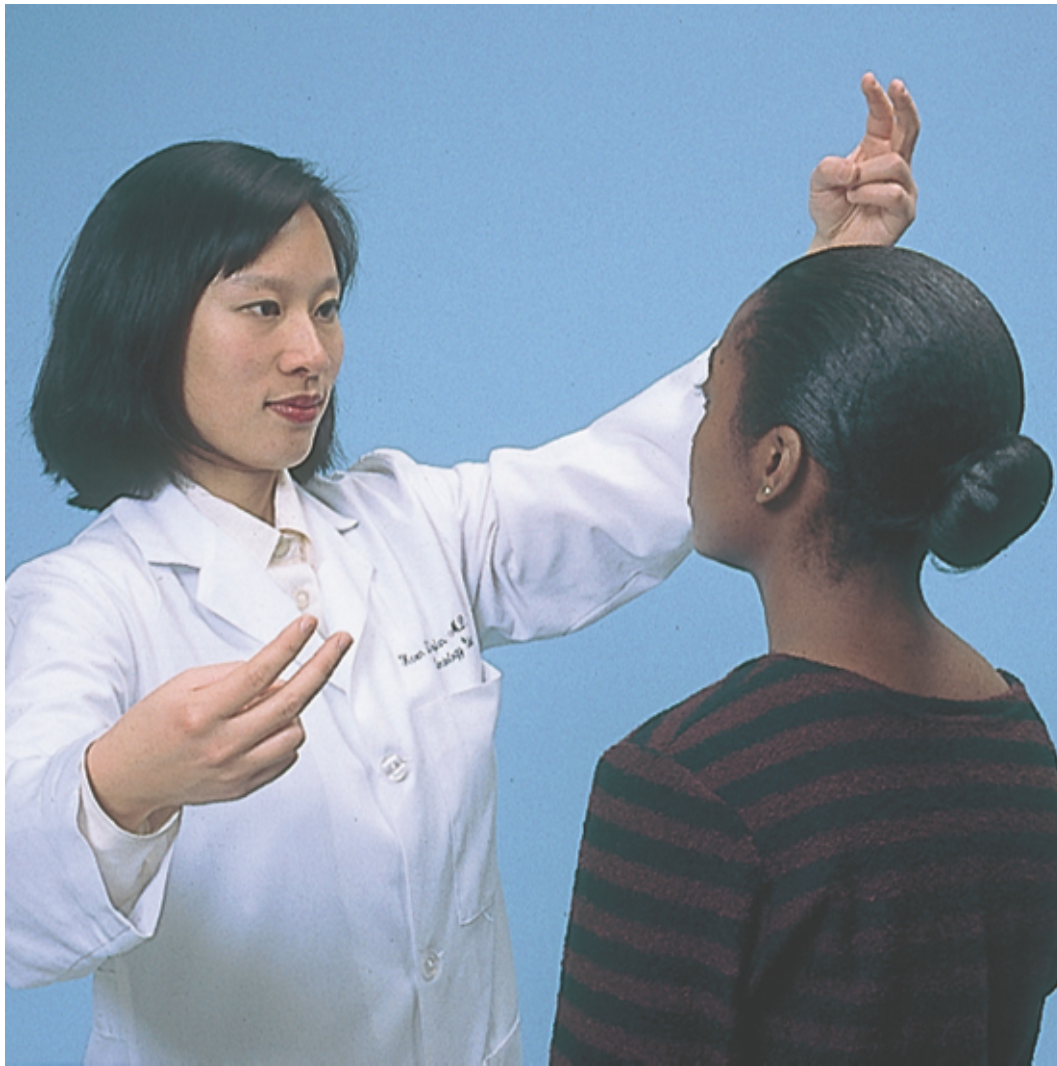

FIGURE 12-12. Starting to test visual fields using static finger wiggle technique.

FIGURE 12-13. Visual field defects. Note that visual fields are diagrammed from the patient's viewpoint.

While in this position, wiggle your fingers and slowly bring your moving fingers forward into the patient's center of view. Ask the patient to tell you as soon as he or she sees your finger movement. Test each clock hour, or at least each quadrant. Test each eye individually and record the extent of visits in each area. Note any abnormal "field cuts" (Figs. 12-13 and 12-14).

Review these patterns in Table 12-2, Visual Field Defects, p. 384.

For example, when the patient's left eye repeatedly does not see your fingers until they have crossed the line of gaze, a left *homonymous hemianopsia* is present.

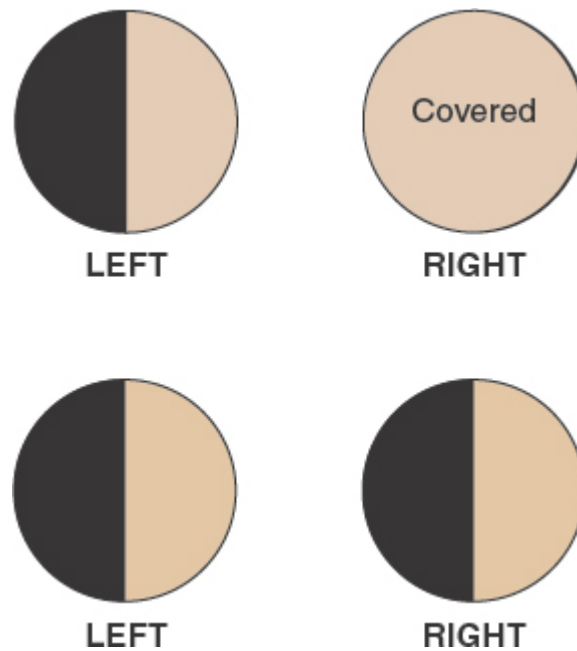

FIGURE 12-14. Visual field defects in a patient with left homonymous hemianopia.

Color Vision

Testing for color vision can be particularly helpful in ruling out damage to the optic nerve, which often exhibits red-green color deficits and red color desaturation. Generally, pseudoisochromatic color plates can be used to screen for color vision defects (Fig. 12-15). Ask the patient to identify the colored figure embedded in a background of the plate. With normal color vision, the patient will be able to detect the hue difference between figure and background and, as a result, can easily read the figure.

FIGURE 12-15. A pseudoisochromatic color plate for assessing color vision. (From Savino PJ, Danesh-Meyer HV. *Color Atlas and Synopsis of Clinical Ophthalmology—Wills Eye Hospital—Neuro-Ophthalmology*. 3rd ed. Wolters Kluwer; 2019, Fig. 1–3b.)

Persons with defective color vision may fail to distinguish between figure and background colors in a pseudoisochromatic test and hence fail to read the figures.

Contrast Sensitivity

A method for testing contrast sensitivity is to have the patient observe a bright red object (a pen cap or a bottle cap). After alternating cover of the right and left eye, you can ask the patient if the color saturation is equal in both eyes. If the color is less saturated in one of the eyes, you can ask the patient to describe what percent brightness the less saturated color would be in comparison to the full color saturation observed in the contralateral eye.

Though the most commonly recognized color vision abnormalities are *sex-linked congenital red-green deficiencies*, other color vision and contrast sensitivity anomalies can reflect acute or chronic optic nerve or retinal disease.

Eye Position and Alignment

Stand in front of the patient and survey the eyes for position and alignment. If one or both eyes seem to protrude, have the patients look up and assess the axial projection of the eyes from below, looking from the nostrils in a “worm’s eye view” using other facial landmarks as a guide (see p. 372).

Abnormalities in eye movements include *esotropia* (inward deviation), *exotropia* (outward deviation), *hypertropia* (upward deviation), and *hypotropia* (downward deviation) of the eyes.

Hyper- or hypoglobus may refer to deviation in the globe position, which may result from congenital abnormalities, lacrimal gland enlargement, mucocele, or ocular tumors.

Abnormal protrusion or *proptosis* may be due to thyroid eye disease, congenital abnormalities, orbital infections, or ocular tumors.

Eyebrows

Inspect the eyebrows, noting their fullness, hair distribution, and any scaliness of the underlying skin.

Scaliness occurs in seborrheic dermatitis, lateral sparseness in hypothyroidism.

Eyelids

Note the position of the eyelids in relation to the eyeballs. Inspect for the following:

See Table 12-3, Variations and Abnormalities of the Eyelids, p. 385.

- Width of the palpebral fissures
- Edema of the lids
- Color of the lids
- Lesions
- Condition and direction of the eyelashes

- Adequacy of eyelid closure. Look for this especially when the eyes are unusually prominent, when there is facial paralysis, or when the patient is unconscious.

Upslanting palpebral fissures are noted in Down syndrome.

Red inflamed lid margins occur in blepharitis, often with crusting.

Lagophthalmos, or failure of the eyelids to close, which can happen after neuromuscular palsy, trauma, and thyroid eye disease, exposes the corneas to serious damage. These patients should be referred to ophthalmology for urgent evaluation and possible treatment.

Lacrimal Apparatus

Briefly and gently *inspect the regions of the lacrimal gland and lacrimal sac* for swelling.

Look for excessive tearing or dryness of the eyes. Assessment of dryness or nasolacrimal duct obstruction may require special testing by an ophthalmologist.

See Table 12-4, Lumps and Swellings in and Around the Eyes, p. 386.

Excessive tearing may be from increased production, caused by conjunctival inflammation or corneal irritation, or impaired drainage, caused by *ectropion* (p. 385) and/or nasolacrimal duct obstruction. Dryness from impaired secretion is seen in Sjögren syndrome.

See Table 12-1, Red Eyes, pp. 382–383.

Conjunctiva and Sclera

Ask the patient to look up as you depress the lower lid with your thumbs, exposing the sclera and conjunctiva (Fig. 12-16). Inspect for color and the vascular pattern against the white scleral background. The slight vascularity of the sclera in Figure 12-16 is normal and present in most people. Look for

any nodules or swelling (**chemosis**). If you need a fuller view of the eye, rest your thumb and finger on the bones of the cheek and brow, respectively, and spread the lids. Ask the patient to look to each side and down. This technique gives you a good view of the sclera and bulbar conjunctiva, but not of the palpebral conjunctiva of the upper lid. For this, you need to evert the lid (see pp. 378–379). Jaundice is shown in [Figure 12-17](#).



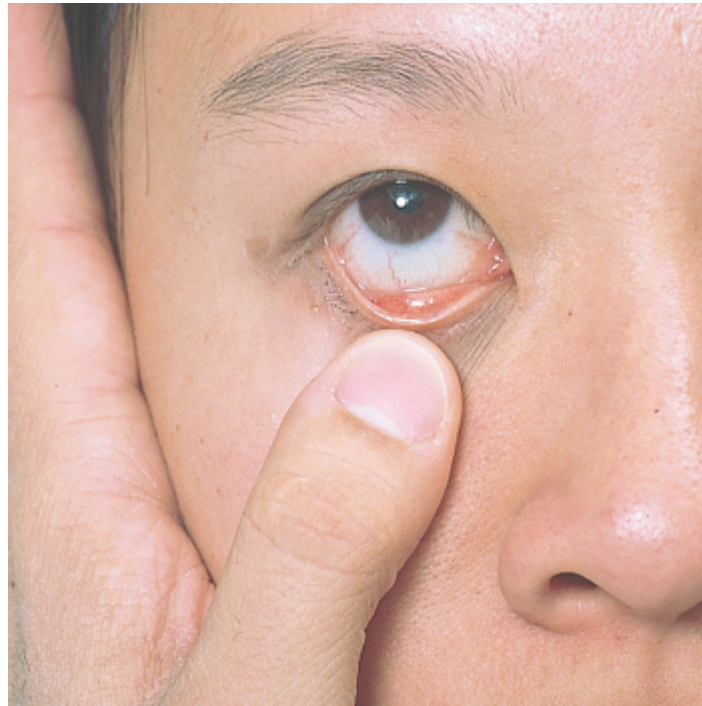

FIGURE 12-16. Inspecting the sclera and conjunctiva.



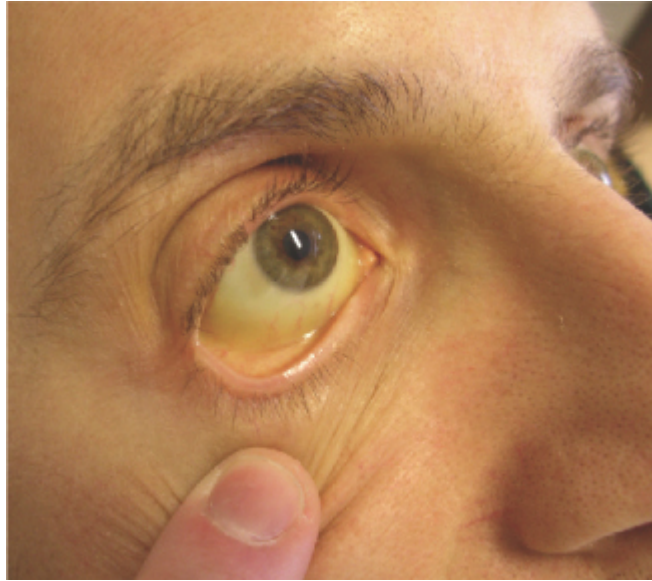

FIGURE 12-17. A yellowish discoloration of the sclera indicating jaundice. (From Weksler BB et al. *Wintrobe's Atlas of Clinical Hematology*. 2nd ed. Wolters Kluwer; 2018, Fig. 3-61a.)

Cornea and Lens

With oblique lighting, *inspect the cornea* of each eye for opacities. Note any opacities in the lens that may be visible through the pupil.

See [Table 12-5](#), [Opacities of the Cornea and Lens](#), p. 387.

Iris

At the same time, *inspect each iris*, which is the colored ring of the eye underneath the cornea. The markings should be clearly defined. With your light shining directly from the temporal side, look for a crescentic shadow on the medial side of the iris ([Fig. 12-18](#)). Because the iris is normally fairly flat and forms a relatively open angle with the cornea, this lighting casts no shadow.

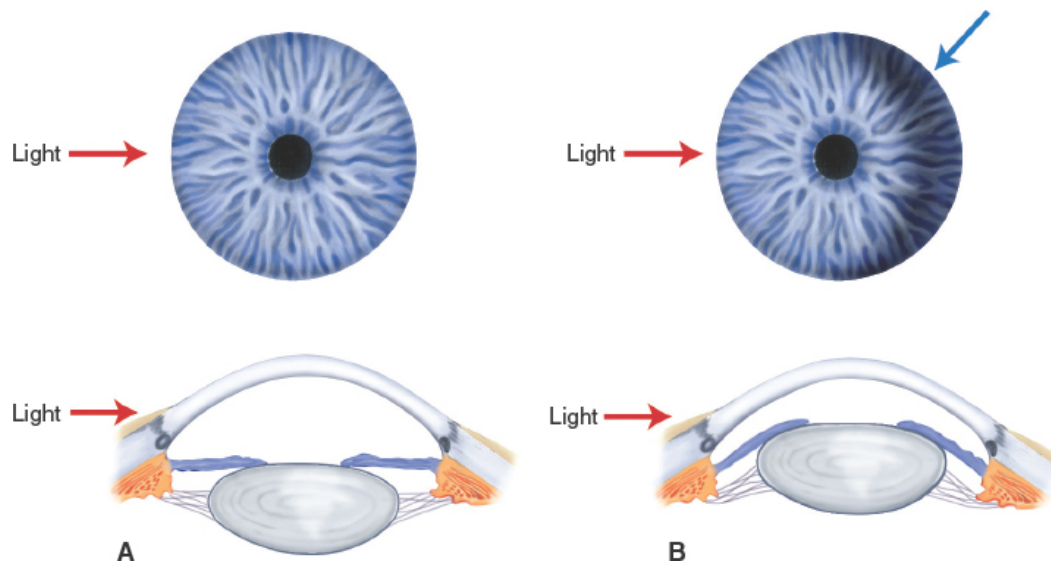

FIGURE 12-18. Oblique light illumination for estimating depth of the anterior chamber. **A:** A light source illuminates the iris from the temporal side. With a deep chamber, nearly the entire iris is illuminated. **B:** When the iris is bowed forward, only the proximal portion is illuminated, and a shadow is seen in the distal half on the nasal side (blue arrow).

Occasionally, the iris bows abnormally far forward, forming a very narrow angle with the cornea. The light then casts a crescentic shadow (Fig. 12-18). This narrow angle increases the risk for acute *narrow-angle glaucoma*, a sudden increase in intraocular pressure when drainage of the aqueous humor is blocked.

In *open-angle glaucoma*, the common form of glaucoma, the normal spatial relation between iris and cornea is preserved and the iris is fully lit.

Pupils

In dim light, *inspect* the size, shape, and symmetry of *both pupils*. Measure the pupils with a card showing black circles of varying sizes, and test the light reaction. Note if the pupils are large (>5 mm), small (<3 mm), or unequal (Fig. 12-19). **Miosis** refers to constriction of the pupils, **mydriasis** to dilation.

Simple **anisocoria**, or a difference in pupillary diameter ≥ 0.4 mm without a known pathologic cause, can be visible in approximately 20% of healthy

people, though rarely exceeds 1 mm.¹⁷ Simple anisocoria is considered benign if it is equal in dim and bright light, and there is brisk pupillary constriction to light (the light reaction).

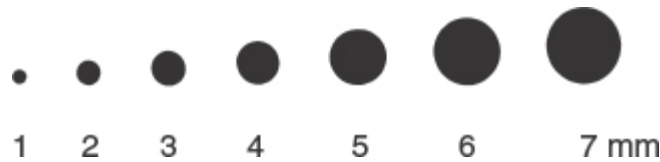

FIGURE 12-19. Pupillary sizes.

Compare benign anisocoria with Horner syndrome, oculomotor nerve paralysis, and tonic pupil. See Table 12-6, Pupillary Abnormalities, p. 388.

Light Reaction.

In dim light, test the pupillary reaction to light. Ask the patient to look into the distance, and shine a bright light obliquely into each pupil in turn. Both the distant gaze and the oblique lighting help to prevent a near reaction. Look for:

- The *direct reaction* (pupillary constriction in the same eye)
- The *consensual reaction* (pupillary constriction in the opposite eye)

Always darken the room and use a bright light before deciding that a light reaction is abnormal or absent.

Near Reaction.

If the reaction to light is impaired or questionable, test the near reaction in both dim and normal light. Testing one eye at a time makes it easier to concentrate on pupillary responses, without the distraction of extraocular muscles (EOMs). Hold your finger or pencil about 10 cm from the patient's eye. Ask the patient to look alternately at it and into the distance directly behind it. Watch for pupillary constriction with near effort and convergence of the eyes. The third component of the near reaction, accommodation of the lens that brings the near object into focus, is not visible.

Testing the near reaction is helpful in diagnosing Argyll Robertson, tonic (Adie) pupils, and other neurologic syndromes

(see p. 388).

See Table 12-6, Pupillary Abnormalities, p. 388.

Extraocular Muscles

Standing about 2 ft directly in front of the patient, shine a light into the patient's eyes and ask the patient to look at it. *Inspect the light reflection in the corneas.* They should be visible slightly nasal to the center of the pupils (Fig. 12-20).

Asymmetry of the corneal reflections indicates a deviation from normal ocular alignment. A temporal light reflection on one cornea, for example, indicates a nasal deviation of that eye.



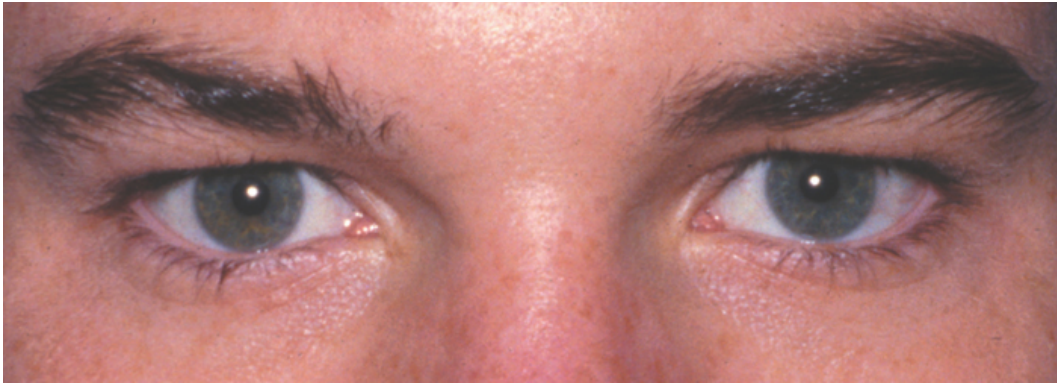

FIGURE 12-20. Inspecting light reflection in the corneas.

A cover–uncover test may reveal a slight or latent muscle imbalance not otherwise seen; this is particularly useful in examining children (see p. 389).

Now assess the EOMs, looking for:

- The normal *conjugate* movements of the eyes in each direction. Note any deviation from normal (**strabismus**), or *dysconjugate* gaze.
- *Nystagmus*, a fine rhythmic oscillation of the eyes. A few beats of nystagmus on extreme lateral gaze are normal. If you see this, bring your finger in to within the field of binocular vision and look again.
- *Lid lag* as the eyes move from up to down.

See [Table 12-7](#), Dysconjugate Gaze, p. 389.

Sustained nystagmus within the binocular field of gaze is seen in congenital disorders, labyrinthitis, cerebellar disorders, and drug toxicity. See [Table 24-6](#), Nystagmus, pp. 918–919.

In the lid lag of hyperthyroidism, a rim of sclera is visible above the iris with downward gaze ([Fig. 12-23](#)).

Test the Six EOMs.

Ask the patient to follow your finger or pencil as you sweep through the six cardinal directions of gaze. Making a wide H in the air, lead the patient's gaze ([Fig. 12-21](#)):



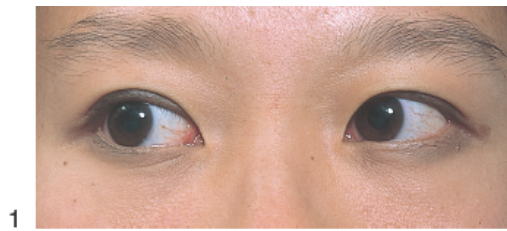

1

1. to the patient's extreme right,



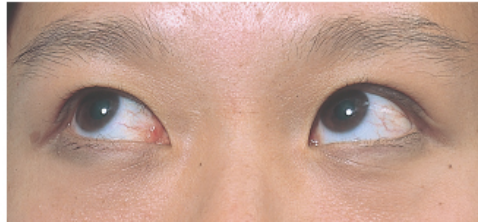

2

2. to the right and upward, and



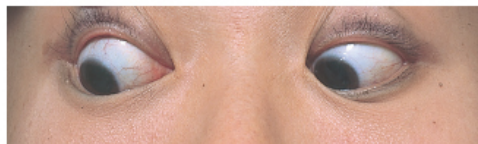

3

3. down on the right; then



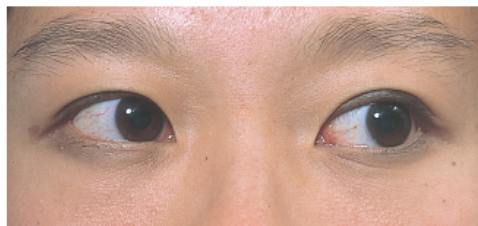

4

4. without pausing in the middle,
to the extreme left,



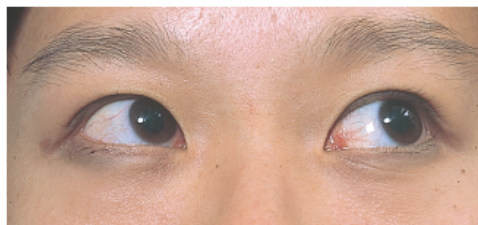

5

5. to the left and upward, and



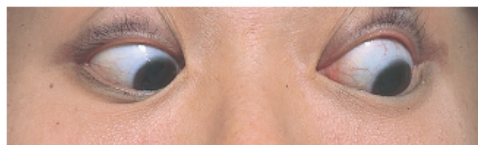

6

6. down on the left.

FIGURE 12-21. Test extraocular movements.

Review Box 12-2, Extraocular Muscles and Actions, p. 360.

Pause during vertical and lateral gaze to detect nystagmus. Move your finger or pencil at a comfortable distance from the patient. Because middle-aged or older adults may have difficulty focusing on near objects, increase this

distance. Some patients move their heads to follow your finger. If necessary, hold the head in the proper midline position.

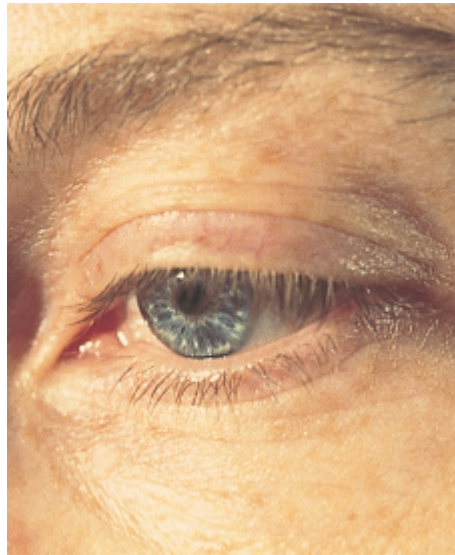

FIGURE 12-22. Normal upper lid overlap on downward gaze.

If you suspect lid lag or hyperthyroidism, ask the patient to follow your finger again as you move it slowly from up to down in the midline. The upper eyelid should overlap the iris slightly throughout this movement as shown in [Figure 12-22](#). [Figure 12-23](#) shows *proptosis*.



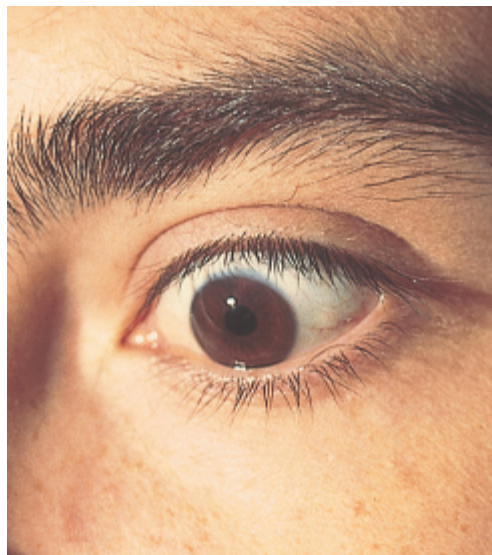

FIGURE 12-23. Lid lag. Note visible rim of sclera on downward gaze caused by proptosis.

Note the rim of sclera from *proptosis*, an abnormal protrusion of the eyeballs in hyperthyroidism, leading to a characteristic “stare” on frontal gaze. If unilateral, consider an *orbital tumor* or *retrobulbar hemorrhage* from trauma.

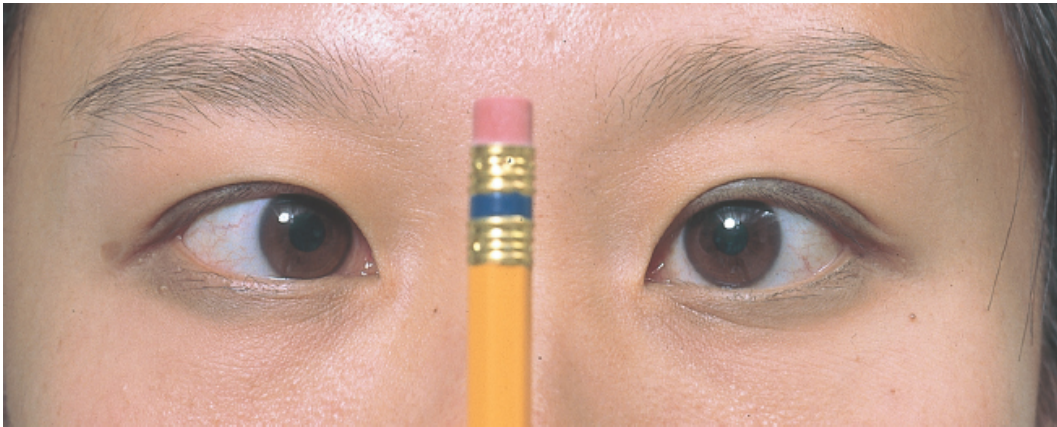

FIGURE 12-24. Testing for convergence.

Finally, if the near reaction has not already been tested, *test for convergence*. Ask the patient to follow your finger or pencil as you move it in toward the bridge of the nose. The converging eyes normally follow the object to within 5 cm to 8 cm of the nose (Fig. 12-24).

Ophthalmoscopic (Funduscopy) Examination

In general health care, examine your patients' eyes without dilating their pupils. Therefore, your view is limited to the posterior structures of the retina, which can obscure important neurologic findings. To see more peripheral structures, to evaluate the macula well, or to investigate unexplained visual loss, consider referral to ophthalmologists for pupillary dilatation with mydriatic drops.

Contraindications for mydriatic drops include (1) head injury and coma, since continuing observations of pupillary reactions are essential, and (2) any suspicion of narrow-angle glaucoma. Pregnancy and breastfeeding are relative contraindications for administration of mydriatic drops.

This section describes how to use the traditional direct ophthalmoscope. Of note, some medical offices may use a PanOptic direct ophthalmoscope. The PanOptic direct ophthalmoscope allows clinicians to view the retina, even when the pupils are not dilated. It provides a five-fold greater view of the fundus than the traditional direct ophthalmoscope, enables a 25-degree field of view, and increases the examining distance between the patient and the clinician. Since most clinical settings still use the traditional direct ophthalmoscope, it is emphasized in [Box 12-3](#).

Using the ophthalmoscope to visualize the fundus is one of the most challenging skills of physical examination. With feedback and dedicated practice of proper technique, the fundus, optic disc, and retinal vessels will come into focus. Remove your glasses unless you have marked nearsightedness or severe astigmatism, or your refractive error makes it difficult to see the fundi. Review the components of the ophthalmoscope (see [Chapter 4](#), Physical Examination, pp. 116–118) and follow the steps for using the ophthalmoscope. With commitment and repetition, your examination skills will improve over time.

Box 12-3. Steps for Using the Ophthalmoscope

- Darken the room. Switch on the ophthalmoscope light and turn the lens disc until you see the large round beam of white light. Shine the light on the back of your hand to check the type of light, its desired brightness, and the electrical charge of the ophthalmoscope.
- Turn the focusing wheel to the 0 diopter. (*A diopter is a unit that measures the power of a lens to converge or diverge light.*) At this diopter, the lens neither converges nor diverges light. Keep your finger on the edge of the lens disc so that you can turn the focusing wheel to focus the lens when you examine the fundus.
- *Hold the ophthalmoscope in your right hand and use your right eye to examine the patient's right eye; hold it in your left hand and use your left eye to examine the patient's left eye.* This keeps you from bumping the patient's nose and gives you more mobility and closer range for visualizing the fundus. With practice, you will become accustomed to using your nondominant eye.
- *Hold the ophthalmoscope firmly braced against the medial aspect of your bony orbit, with the handle tilted laterally at about 20 degrees slant from the vertical. Check to make sure you can see clearly through the aperture. Instruct the patient to look slightly up and over your shoulder at a point directly ahead on the wall.*
- *Place yourself about 15 inches away from the patient and at an angle 15° lateral to the patient's line of vision.* Shine the light beam on the pupil and look for the orange glow in the pupil—the *red reflex*. Note any opacities interrupting the red reflex. If you are nearsighted and have taken off your glasses, you may need to adjust the focusing

wheel toward the minus/red diopters until the structures you see at a distance is in focus.



Examiner at 15° angle from patient's line of vision, eliciting red reflex.

- Now *place the thumb of your other hand across the patient's eyebrow*, which steadies your examining hand. Keeping the light beam focused on the red reflex, move in with the ophthalmoscope on the 15-degree angle toward the pupil until you are very close to it, almost touching the patient's eyelashes and the thumb of your other hand.
- Try to keep both eyes open and relaxed, as if gazing into the distance, to help minimize any fluctuating blurriness as your eyes attempt to accommodate.
- You may need to lower the brightness of the light beam to make the examination more comfortable for the patient, avoid *hippus* (spasm of the pupil), and improve your observations.

Absence of a red reflex suggests an opacity of the lens (*cataract*) or, possibly, the vitreous (or even an artificial eye). Less commonly, a detached retina; mass; or, in children, a *retinoblastoma* may obscure this reflex.

Now you are ready to inspect the optic disc and the retina. The *optic disc* is a round, yellow-orange to creamy pink structure with a pink neuroretinal rim and central depression that often takes practice to locate. The ophthalmoscope magnifies the normal disc and retina about 15 times and the normal iris about 4 times. The optic disc actually measures about 1.5 mm. Follow the next steps shown in [Box 12-4](#) for this important segment of the physical examination.

When the lens has been removed surgically, its magnifying effect is lost. Retinal structures then look much smaller than usual, and you can see a much larger expanse of the fundus.

Box 12-4. Steps for Examining the Optic Disc and Retina

Optic Disc

- First, locate the optic disc. Look for the round yellowish-orange structure described above, or follow a blood vessel centrally until it enters the disc. The vessel size will help you. The vessel size becomes progressively larger at each branch point as you approach the disc. If you follow each of the branch points back, you will find the nerve.



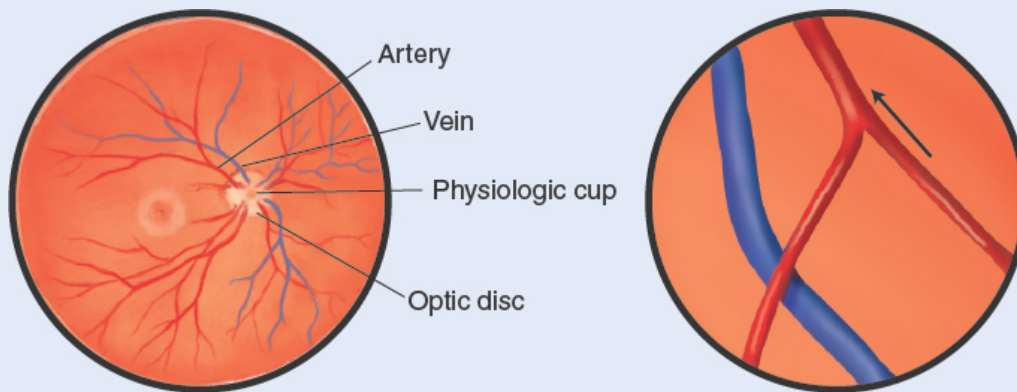

The optic disc and fundus.

- Now, bring the optic disc into sharp focus by adjusting the focusing wheel of your ophthalmoscope. If both you and the patient have no refractive errors, the retina should be in focus at 0 diopters.
- If structures are blurred, rotate the focusing wheel until you find the sharpest focus. For example, if the patient is myopic (nearsighted), rotate the focusing wheel counterclockwise to the minus/red diopters; in a hyperopic (farsighted) patient, move the focusing wheel clockwise to the plus/green diopters. You can correct your own refractive error in the same way.
- Inspect the optic disc. Note the following features:
 - The sharpness or clarity of the disc outline.
 - The color of the disc, normally yellowish-orange to creamy pink. White or pigmented crescents may ring the disc, a normal finding.
 - The size of the central physiologic cup, if present. It is usually yellowish-white. The horizontal diameter is usually less than half the horizontal diameter of the disc.
 - The comparative symmetry of the eyes and findings in the fundi.

Importance of Detecting Papilledema

Swelling of the optic disc and anterior bulging of the physiologic cup suggest *papilledema* (Fig. 12-25), which is optic nerve head swelling associated with increased intracranial pressure. This pressure is transmitted to the optic nerve, causing stasis of axoplasmic

flow, intra-axonal edema, and swelling of the optic nerve head. Papilledema signals serious disorders of the brain, such as meningitis, subarachnoid hemorrhage, trauma, and mass lesions, so searching for this important disorder is a priority during all your funduscopic examinations (see technique as described on prior page).

Inspect the fundus for *spontaneous venous pulsations* (SVPs), rhythmic variations in the caliber of the retinal veins as they cross the fundus (narrower in systole; wider in diastole), present in 90% of normal patients.

Retina—Arteries, Veins, Fovea, and Macula

- *Inspect the retina*, including arteries and veins as they extend to the periphery, arteriovenous crossings, the fovea, and the macula. Distinguish arteries from veins based on the features listed below.

	Arteries	Veins
Color	Light red	Dark red
Size	Smaller (2/3 to 3/4 the diameter of veins)	Larger
Light reflex (reflection)	Bright	Inconspicuous or absent

- Follow the vessels peripherally in each direction, noting their relative sizes and the character of the arteriovenous crossings.

Identify any lesions of the surrounding retina and note their size, shape, color, and distribution. *As you search the retina, move your head and instrument as a unit, using the patient's pupil as an imaginary fulcrum.* At first, you may lose your view of the retina because your light falls out of the pupil, but you will improve with practice. Lesions of the retina can be measured in terms of “disc diameters” from the optic disc.



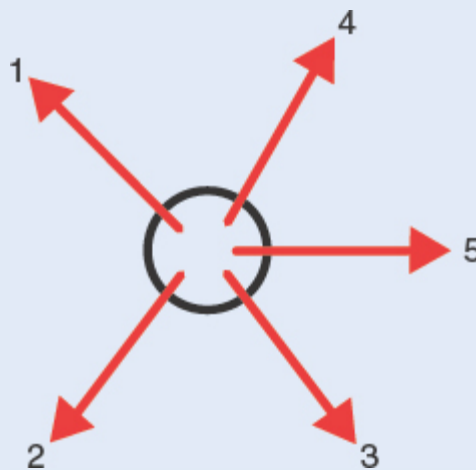

Sequence of inspection from disc to macula (left eye)

- *Inspect the fovea and surrounding macula.* Direct your light beam laterally or ask the patient to look directly into the light. In younger people, the tiny bright reflection at the

center of the fovea helps to orient you; shimmering light reflections in the macular area are common.



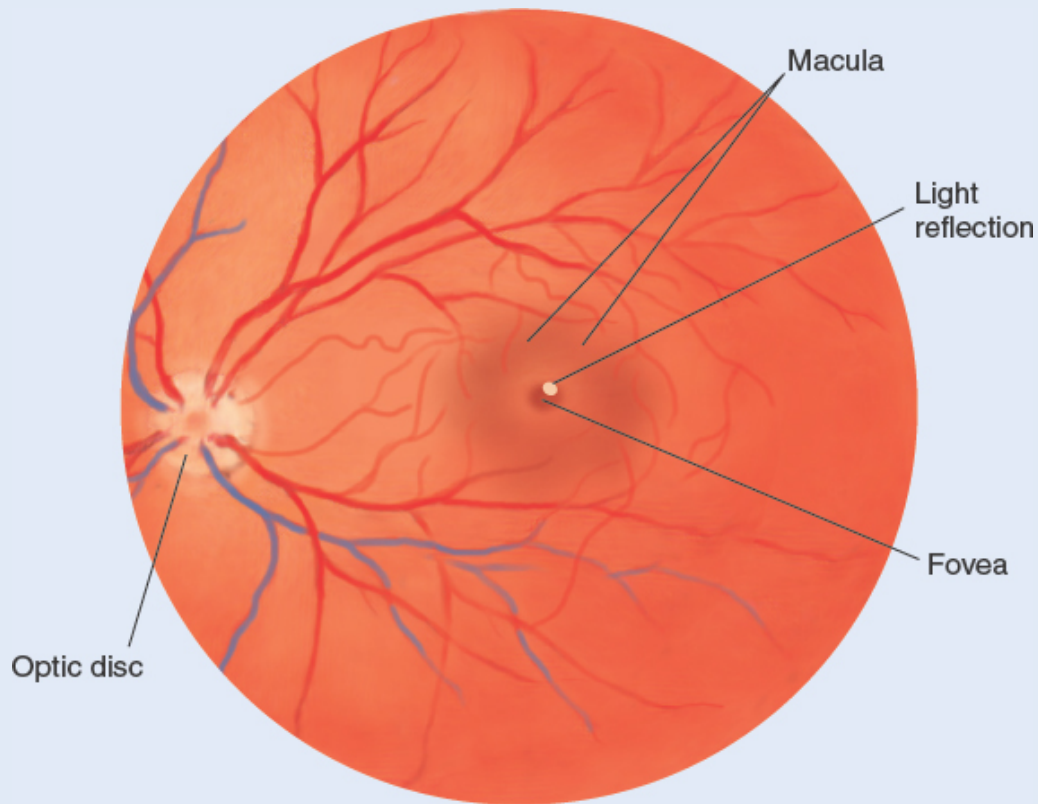

Structures of the left fundus.

- *Inspect the anterior structures.* Look for opacities in the vitreous or lens. Rotate the focusing wheel progressively to diopters of around +10 or +12, so you can focus on the more anterior structures in the eye.

In a *refractive error*, light rays from a distance do not focus on the retina. In *myopia*, they focus anterior to the retina, in *hyperopia*, posterior to it. Retinal structures in a myopic eye look larger than normal.

See [Table 12-8](#), Normal Variations of the Optic Disc, p. 390, and [Table 12-9](#), Abnormalities of the Optic Disc, p. 391.

An enlarged cup suggests chronic open-angle glaucoma.



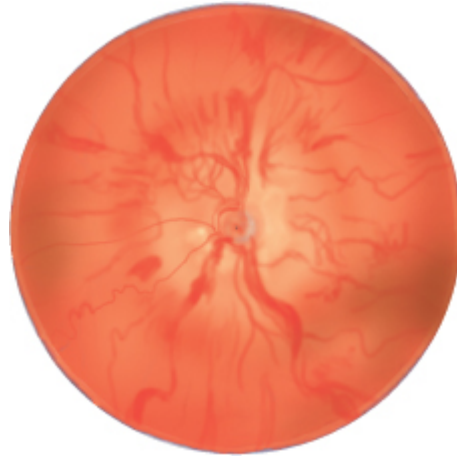

FIGURE 12-25. Papilledema.

Loss of SVPs occurs with high intracranial pressures (above 190 mm H₂O) that change the pressure gradient between cerebral spinal fluid pressure and intraocular pulse pressure in the optic disc. Other causes include glaucoma and retinal vein occlusion.^{19,20}

See [Tables 12-10 to 12-12](#) for information on retinal arteries and AV crossings, spots and streaks in the fundi, and light-colored spots in the fundi.

Macular degeneration is an important cause of poor central vision in older adults. Types include dry atrophic (more common but less severe) and wet exudative, or neovascular. Cellular debris, called *drusen*, may be “hard” and sharply defined, as seen in [Figure 12-26](#), or “soft” and confluent with altered pigmentation (see p. 377).

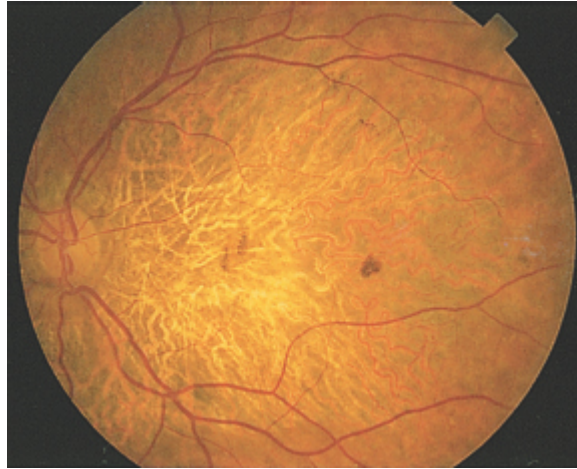

FIGURE 12-26. Hard drusen. (From Tasman W, Jaeger E, eds. *The Wills Eye Hospital Atlas of Clinical Ophthalmology*. 2nd ed. Lippincott Williams & Wilkins; 2001.)

Vitreous floaters are dark specks or strands seen between the fundus and the lens. *Cataracts* are densities in the lens (see p. 387).

SPECIAL TECHNIQUES

Eye Protrusion (Proptosis or Exophthalmos)

For eyes with **exophthalmos** or increased axial projection, stand behind the seated patient and inspect from above. Draw the upper lids gently upward, then compare the protrusion of the eyes and the relationship of the corneas to the lower lids. For objective measurement, ophthalmologists use a Hertel exophthalmometer. This instrument measures the distance between the lateral angle of the orbit and an imaginary line across the most anterior point of the cornea. The upper limits of normal are 20 to 22 mm.^{14,21,22}

Exophthalmos is a common finding in thyroid eye disease and is found in approximately 60% of patients. Other common symptoms of thyroid disease include eyelid retraction (91%), restricted ocular motility (43%), ocular pain (30%), lacrimation (23%), and dry eye (85%).^{14,21,22} See also Table 11-3, Symptoms and Signs of Thyroid Disorders, p. 353.

When protrusion exceeds normal, further evaluation by CT or MRI often follows.¹⁴

Nasolacrimal Duct Obstruction

This test helps identify the cause of excessive tearing. Ask the patient to look up. Press on the lower lid close to the medial canthus, just inside the rim of the bony orbit; this compresses the lacrimal sac (Fig. 12-27). Look for fluid regurgitated out of the puncta into the eye. Avoid this test if the area is inflamed and tender.

Discharge of mucopurulent fluid from the puncta suggests an obstructed nasolacrimal duct or a canaliculitis.



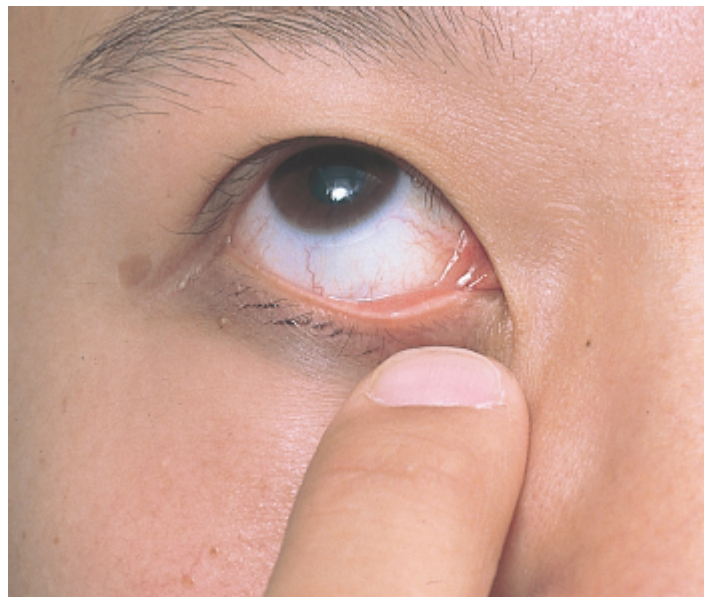

FIGURE 12-27. Expressing tears from the lacrimal sac by compressing the lower lid close to the medial canthus.

Everting Upper Eyelid to Search for Foreign Body

A foreign body in the eye often involves dust, a speck of sand, a paint chip, an insect, or a dislodged eyelash trapped underneath the lid, causing patients to sense something in their eye. Foreign bodies can be superficial, sticking to the eye surface or beneath the lid, or penetrating—usually a piece of metal that pierces the outer cornea or sclera.

To search thoroughly for a foreign body in the eye, evert the upper lid following the steps below.

- Ask the patient to look down and relax the eyes. Be reassuring and use gentle deliberate movements. Raise the upper eyelid slightly so that the lashes protrude, then grasp the upper eyelashes and pull them gently down and forward (Fig. 12-28).
- Then place a small stick such as a tongue blade or an applicator at least 1 cm above the lid margin at the upper border of the tarsal plate. Push down on the tongue blade as you raise the edge of the lid, thus everting the eyelid or turning it “inside out.” Do not press on the eyeball itself (Fig. 12-29).
- Secure the upper lashes against the eyebrow with your thumb and inspect the palpebral conjunctiva (Fig. 12-30). After your inspection, grasp the upper eyelashes and pull them gently forward. Ask the patient to look up. The eyelid will return to its normal position.



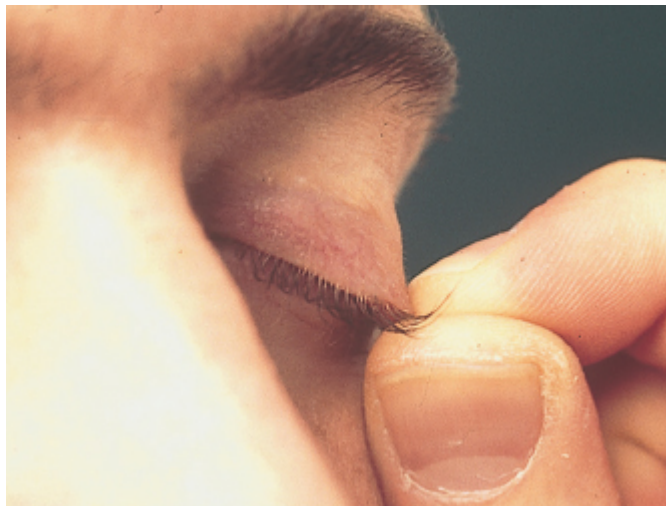

FIGURE 12-28. Start by pulling down on the upper eyelashes.



FIGURE 12-29. Everting the eyelid with the use of a tongue blade.

This view allows you to see the upper palpebral conjunctiva and look for a foreign body that might be lodged there.



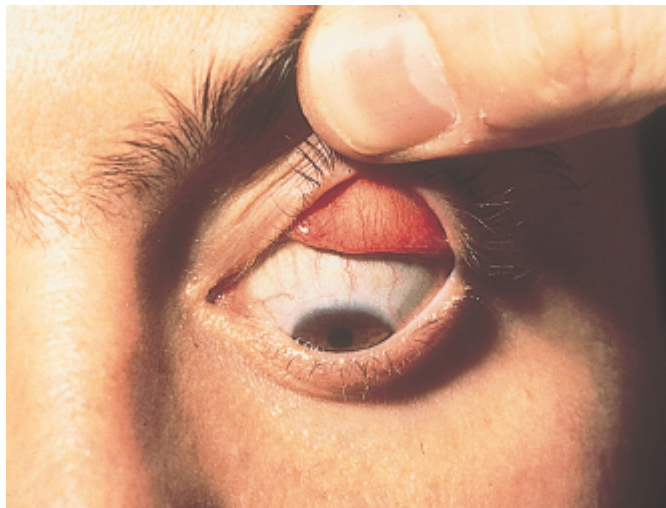

FIGURE 12-30. Securing the everted lid and inspecting the palpebral conjunctiva.

Swinging Flashlight Test

The swinging flashlight test is a clinical test for functional impairment of the optic nerves ([Fig. 12-31](#)). In dim light, note the size of the pupils. After asking the patient to gaze into the distance, swing the beam of a penlight for 1 to 2 seconds first into one pupil, then into the other. Normally, each illuminated eye constricts promptly. The opposite eye also constricts consensually.

In left-sided optic nerve damage, the pupils usually react as follows: When the light beam shines into the normal right eye, there is brisk constriction of both pupils (direct response on the right and consensual response on the left). When the light swings over to the abnormal left eye, partial dilation of both pupils will occur. The afferent stimulus on the left is reduced, so the efferent signals to both pupils are also reduced and a net dilation occurs. This demonstrates an **afferent pupillary defect**, sometimes termed a *Marcus Gunn pupil*.

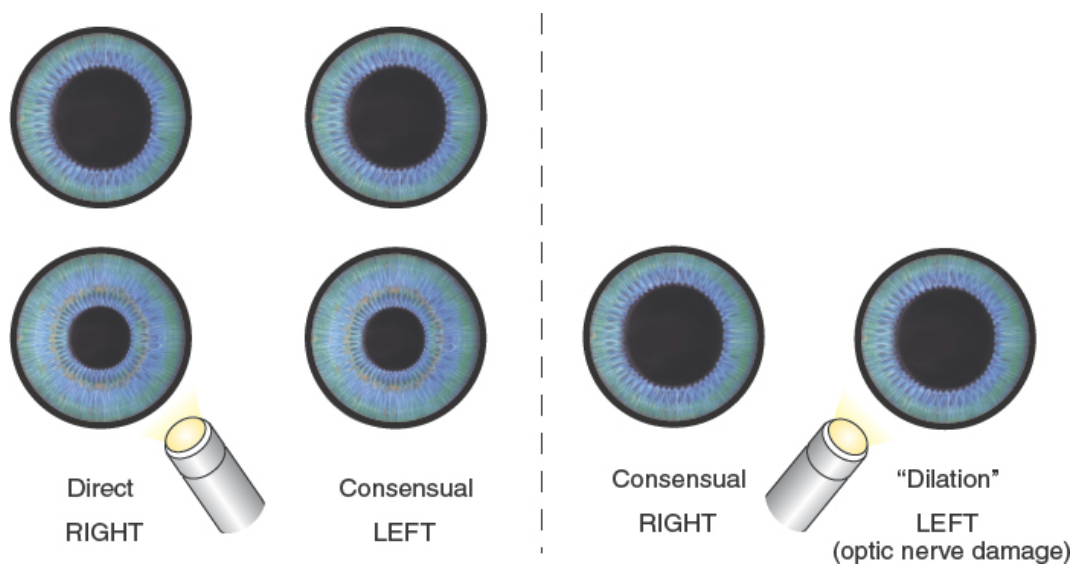

FIGURE 12-31. Swinging flashlight test.

RECORDING YOUR FINDINGS

Initially you may use sentences to describe your findings; later you will use phrases. The style in the next box contains phrases appropriate for most write-ups.

Recording the Head, Eyes, Ears, Nose, and Throat (HEENT) Examination

HEENT: Head—The skull is normocephalic/atraumatic (NC/AT). Hair with average texture. **Eyes**—Visual acuity 20/20 bilaterally. Lids and adnexa appear normal. Sclera white, conjunctiva pink. Pupils are 5 mm constricting to 4 mm, equally round and reactive to light. Disc margins sharp; no hemorrhages or exudates, no arteriolar narrowing. **Ears**—Acuity good to whispered voice. Tympanic membranes (TMs) with good cone of light. Weber midline. AC > BC. **Nose**—Nasal mucosa pink, septum midline; no sinus tenderness. **Throat (or Mouth)**—Oral mucosa pink, dentition good, pharynx without exudates.

Neck—Trachea midline. Neck supple; thyroid isthmus palpable, lobes not felt.

Lymph Nodes—No cervical, axillary, epitrochlear, inguinal adenopathy.

OR

Head—The skull is normocephalic/atraumatic. Frontal balding. **Eyes**—Visual acuity 20/100 bilaterally. Eyelashes with scurf. Sclera white; conjunctiva injected. Pupils constrict 3 mm to 2 mm, equally round and reactive to light. Disc margins sharp; no hemorrhages or exudates. Arteriolar-to-venous ratio (AV ratio) 2:4; no AV nicking. **Ears**—Acuity diminished to whispered voice; intact to spoken voice. TMs clear. **Nose**—Mucosa swollen with erythema and clear drainage. Septum midline. Tender over maxillary sinuses. **Throat**—Oral mucosa pink, dental caries in lower molars, pharynx erythematous, no exudates.

Neck—Trachea midline. Neck supple; thyroid isthmus midline, lobes palpable but not enlarged.

Lymph Nodes—Submandibular and anterior cervical lymph nodes tender, 1 cm × 1 cm, rubbery and mobile; no posterior cervical, epitrochlear, axillary, or inguinal lymphadenopathy.

These findings suggest myopia and mild arteriolar narrowing.

HEALTH PROMOTION AND COUNSELING: EVIDENCE AND RECOMMENDATIONS

Important Topics for Health Promotion and Counseling

- Visual impairment
- Screening for glaucoma
- UV-related eye injuries

Visual Impairment

Visual impairment is defined as having corrected visual acuity of only 20/40 or worse in the better eye, whereas corrected visual acuity of only 20/200 or worse in the better eye defines legal blindness.²³ More than 12 million Americans age 40 and older are visually impaired, and more than 1 million are legally blind.²⁴ Non-Hispanic whites, women, and older adults are most affected by visual impairment and blindness. The major causes of visual impairment are *cataracts* (affecting more than 25 million adults), *age-related macular degeneration* (affecting nearly 2 million adults), *glaucoma* (affecting over 2 million adults), and *diabetic retinopathy* (affecting nearly 5 million adults).²³ Visual impairment is associated with decreased functional capacity, poor quality of life, loss of independent living, falls, cognitive decline, family stress, and increased risk for premature death and experiencing other medical comorbidities.²⁵ However, more than 80% of visually impaired Americans could achieve good visual acuity with correction.²⁶ Because onset can be gradual, those affected may not recognize their visual decline. Although acknowledging that numerous treatments can improve visual acuity with only small risks of harm, the U.S. Preventive Services Task Force (USPSTF), in 2016, found insufficient evidence to recommend screening for impaired visual acuity in older adults, issuing a grade I recommendation.²⁷ In contrast, the American Academy of Ophthalmology strongly recommends a comprehensive screening medical eye examination, including testing visual acuity and visual fields, funduscopy examination, and intraocular pressure measurement, for all adults.²⁸ The

recommended frequency for these examinations depends upon age and risk factors. Assessing vision is a standard component of a thorough physical examination.

Screening for Glaucoma






Primary open-angle glaucoma (POAG) is a leading cause of visual impairment and blindness in the United States, affecting more than 2.5 million adults, including roughly 2% of adults older than age 40 years.^{29,30} More than half are unaware of having the disease. In POAG, there is gradual loss of vision in the peripheral visual fields, resulting from loss of retinal ganglion cell axons. Retinal examination reveals pallor and increasing size of the optic cup, which can enlarge to more than half the diameter of the optic disc. Risk factors include age ≥ 65 years, African American ethnicity, diabetes, myopia, and ocular hypertension (intraocular pressure [IOP] is ≥ 21 mm Hg). Not all people with POAG have elevated IOP, and those with elevated IOP may not develop visual impairment. Further, diagnosis of optic disc enlargement is variable, even among experts. Nonetheless, glaucoma can be successfully treated with medical and surgical interventions, despite possible adverse events like eye irritation and cataracts. In 2013, the USPSTF found insufficient evidence for general glaucoma screening by primary care physicians due to the complexities of diagnosis and treatment, giving only a grade I recommendation.³⁰ However, the American Academy of Ophthalmology strongly recommends periodic glaucoma testing, with a baseline examination starting at the age of 40, but possibly earlier for at-risk patients.³¹

UV-Related Eye Injuries

Ultraviolet (UV) light can damage the eyes and cause skin cancers on the eyelids, including basal cell carcinoma, squamous cell carcinoma, and melanoma. In addition, there is some evidence that UV light is associated with the development of cataracts. Furthermore, directly staring at the sun can cause solar retinopathy. Recommended preventive actions include use of sunscreen on the face and eyelids and wearing sunglasses during exposure to direct sunlight.³²

See Regular Use of Sunscreen in Chapter 10, Skin, Hair, and Nails, p. 302.

Table 12-1. Red Eyes

	Conjunctivitis	Subconjunctival Hemorrhage	Corneal Injury or Infection	Acute Iritis	Acute Angle Closure Glaucoma
					
Pattern of Redness	Conjunctival injection: diffuse dilatation of conjunctival vessels with redness that tends to be maximal peripherally	Leakage of blood outside of the vessels, producing a homogeneous, sharply demarcated, red area that resolves over 2 wks	Ciliary injection: The deeper vessels radiating from the limbus are dilated, creating a reddish violet flush. Ciliary injection is an important sign of these three conditions but is not always visible. The eye may be diffusely red instead. Other signs of these serious disorders are pain, decreased vision, unequal pupils, and a clouded cornea.		
Pain	Mild discomfort rather than pain	Absent	Moderate to severe, superficial	Moderate, aching, deep, photophobia	Severe, aching, deep, severe photophobia
Vision	Not affected except for temporary mild blurring due to discharge	Not affected	Usually decreased	Decreased	Decreased
Ocular Discharge	Watery, mucoid, or mucopurulent	Absent	Watery or purulent	Absent	Absent
Pupil	Not affected	Not affected	Not affected unless iritis develops	Small and irregular	Dilated, fixed
Cornea	Clear	Clear	Changes depending on cause, often with epithelial defect. May have corneal opacity if infection involved.	Clear or slightly clouded; injection confined to corneal limbus	Steamy, cloudy
Significance	Bacterial, viral, and other infections; highly contagious; allergy; irritation	Often none. May result from trauma, bleeding disorders, or sudden increase in venous pressure, as from cough	Abrasions, and other injuries; viral and bacterial infections	Associated with systemic infection, herpes zoster, tuberculosis, or autoimmune diseases; refer promptly	Acute increase in intraocular pressure constitutes an emergency

Source: Lebowitz HM. *N Engl J Med*. 2000;343(5):345-351. Copyright © 2000 Massachusetts Medical Society. Reprinted with permission from Massachusetts Medical Society.

Table 12-2. Visual Field Defects

Visual Field Defects

1. **Horizontal Defect** Occlusion of a branch of the central retinal artery may cause a horizontal (altitudinal) defect. Ischemia of the optic nerve can produce a similar defect.



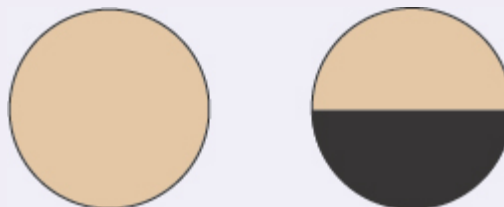

2. **Blind Right Eye (Right Optic Nerve)** A lesion of the optic nerve and, of course, of the eye itself, produces unilateral monocular blindness.



3. **Bitemporal Hemianopsia (Optic Chiasm)** A lesion at the optic chiasm (such as a pituitary tumor), may involve only fibers crossing over to the opposite side. Since these fibers originate in the nasal half of each retina, visual loss involves the temporal half of each field.

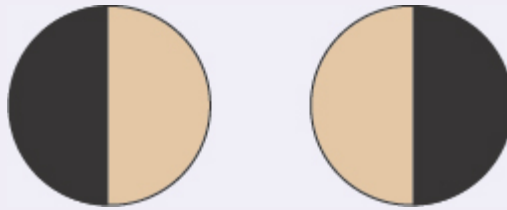

4. **Left Homonymous Hemianopsia (Right Optic Tract)** A lesion of the optic tract, interrupts fibers originating on the same side of both eyes. Visual loss in the eyes is, therefore, similar (homonymous) and involves half of each field (hemianopsia).



5. **Homonymous Left Superior Quadrantic Defect (Right Optic Radiation, Partial)** A partial lesion of the optic radiation in the temporal lobe, may involve only a portion of the nerve fibers, producing, for example, a homonymous quadrantic ("pie in the sky") defect.





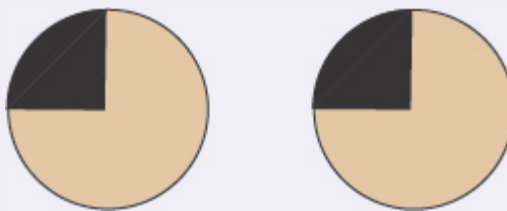

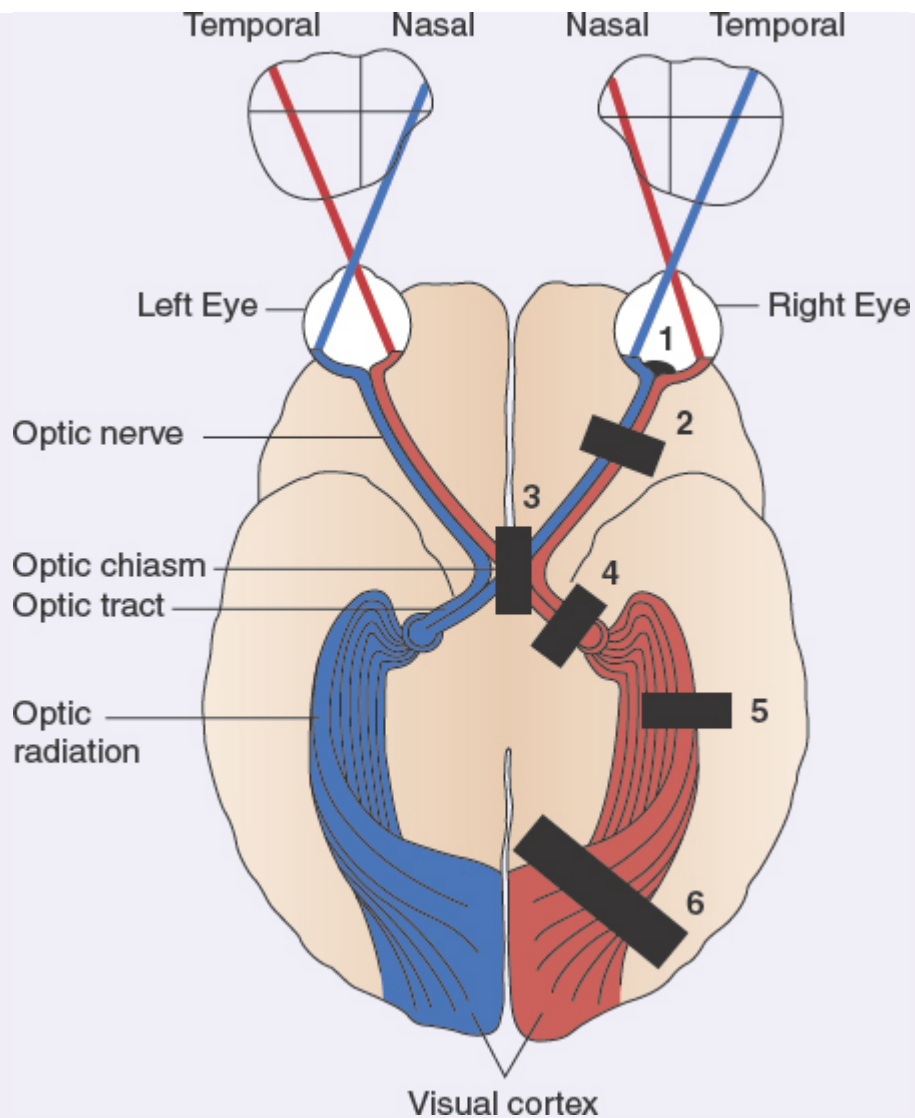

6. **Left Homonymous Hemianopsia (Right Optic Radiation)** A complete interruption of fibers in the optic radiation, produces a visual defect similar to that produced by a lesion of the optic tract.

Table 12-3. Variations and Abnormalities of the Eyelids



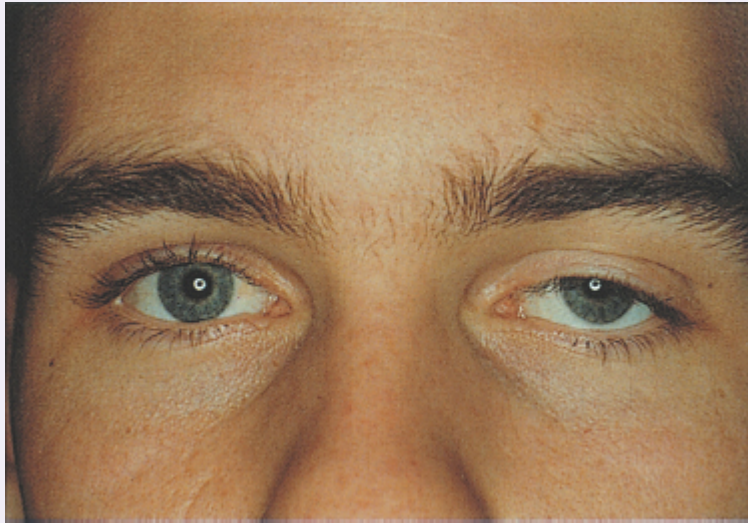

Ptosis

Ptosis is a drooping of the upper lid. Causes include senescence, myasthenia gravis, damage to the oculomotor nerve (CN III), and damage to the sympathetic nerve supply (Horner syndrome). A weakened muscle, relaxed tissues, and the weight of herniated fat may cause senile ptosis. Ptosis may also be congenital.



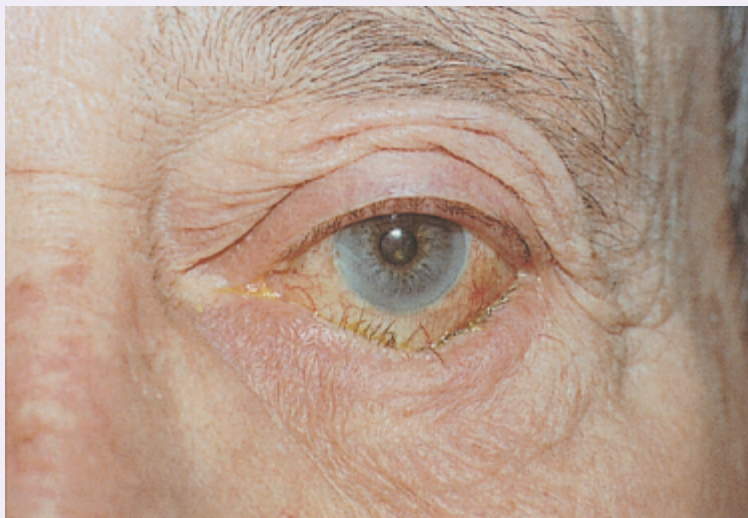

Entropion

Entropion, more common in the elderly, is an inward turning of the lid margin. The lower lashes, which are often invisible when turned inward, irritate the conjunctiva and lower cornea. This is different from **trichiasis** where there is aberrant inward growth of the eyelashes, but the eyelid position remains normal. Ask the patient to squeeze the lids together and then open them; then check for an entropion that is less obvious.



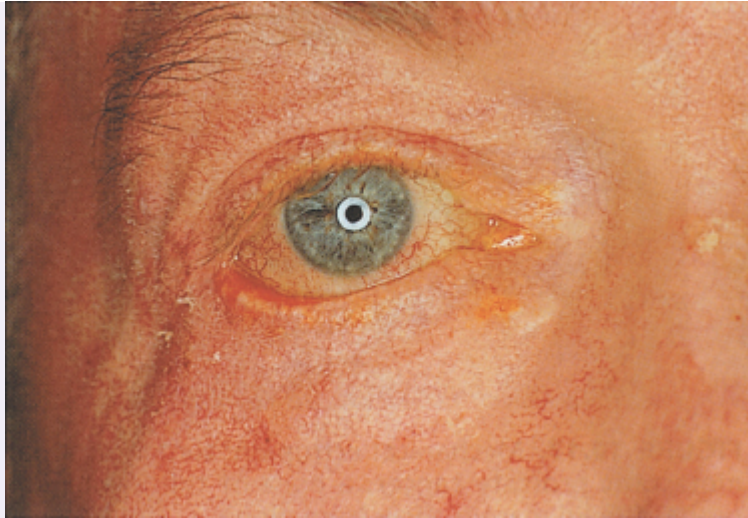

Ectropion

In ectropion, the lower lid margin turns outward, exposing the palpebral conjunctiva. When the punctum of the lower lid turns outward, the eye no longer drains well, and tearing occurs. Ectropion is also more common in older adults.



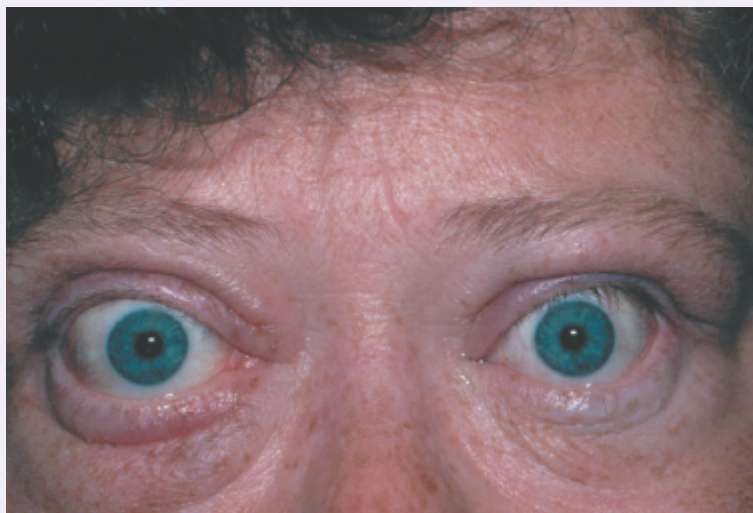

Lid Retraction and Exophthalmos

A wide-eyed stare suggests retracted eyelids. Note the rim of sclera between the upper lid and the iris. Retracted lids and “lid lag” when eyes move from up to down markedly increase the likelihood of hyperthyroidism, especially when accompanied by a fine tremor, moist skin, and heart rate >90 beats/min.¹³

Exophthalmos describes protrusion of the eyeball, a common feature of thyroid eye disease, triggered by autoreactive T lymphocytes. In this disorder, there is a spectrum of eye changes, ranging from lid retraction to extraocular muscle dysfunction, dry eyes, ocular pain, and lacrimation. Changes do not always progress. In unilateral exophthalmos, consider thyroid eye disease (though usually bilateral), trauma, orbital tumor, and granulomatous disorders.¹⁴

Source of photos: *Ptosis, Ectropion, Entropion*—Tasman W, Jaeger E, eds. *The Wills Eye Hospital Atlas of Clinical Ophthalmology*. 2nd ed. Lippincott Williams & Wilkins; 2001.

Table 12-4. Lumps and Swellings in and Around the Eyes



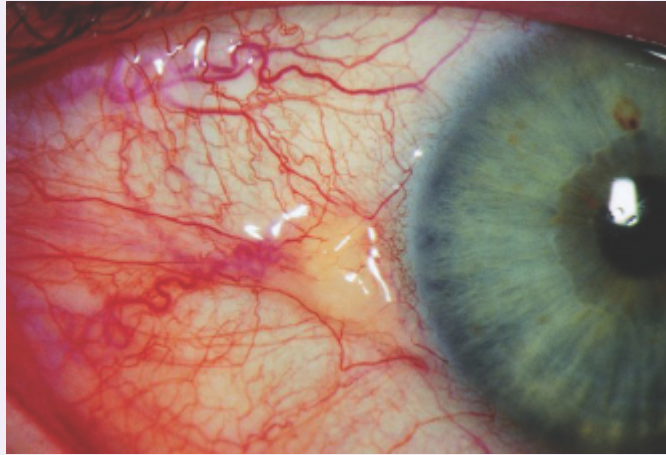

Pinguecula

A harmless yellowish triangular nodule in the bulbar conjunctiva on either side of the iris. Appears frequently with aging, first on the nasal and then on the temporal side.



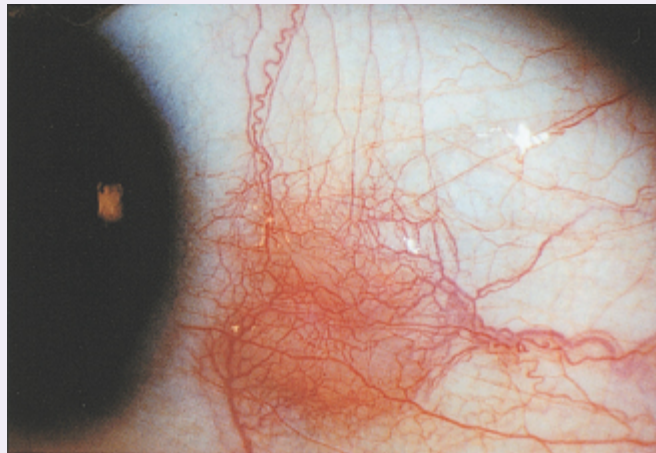

Episcleritis

A benign, usually painless localized ocular inflammation of the episcleral vessels. Vessels appear movable over the scleral surface. May be nodular or show only redness and dilated vessels.



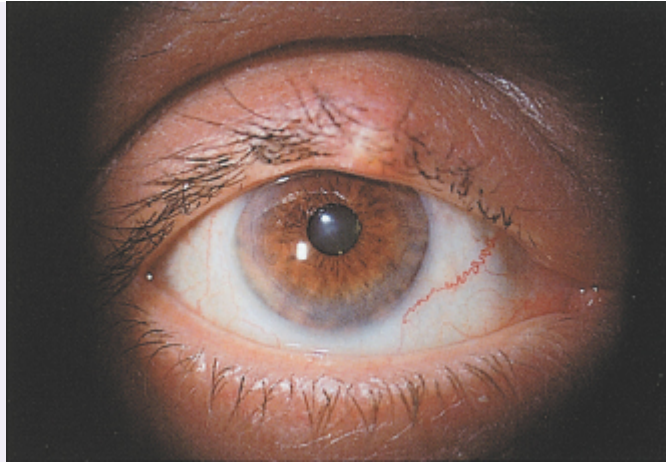

Stye (Hordeolum)

A painful, tender, red infection at the inner or outer margin of the eyelid, usually from *Staphylococcus aureus* (at the inner margin—from an obstructed meibomian gland; at the outer margin—from an obstructed eyelash follicle or tear gland).



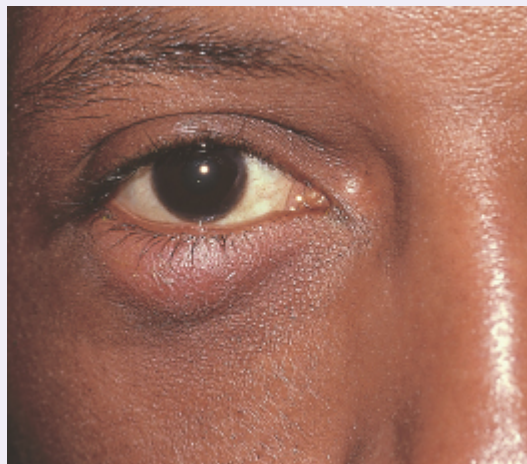

Chalazion

A subacute nontender, usually painless nodule caused by a blocked meibomian gland. May become acutely inflamed but, unlike a stye, usually points inside the lid rather than on the lid margin.



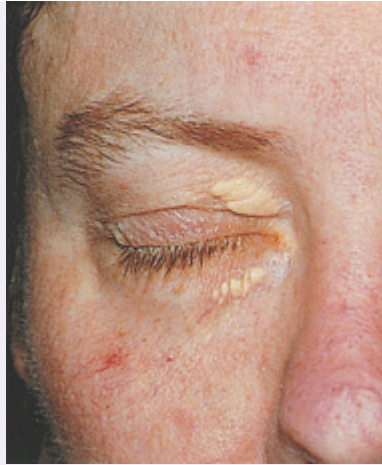

Xanthelasma

Slightly raised, yellowish, well-circumscribed cholesterol-filled plaques that appear along the nasal portions of one or both eyelids. Half of affected patients have hyperlipidemia; it is also common in primary biliary cirrhosis.

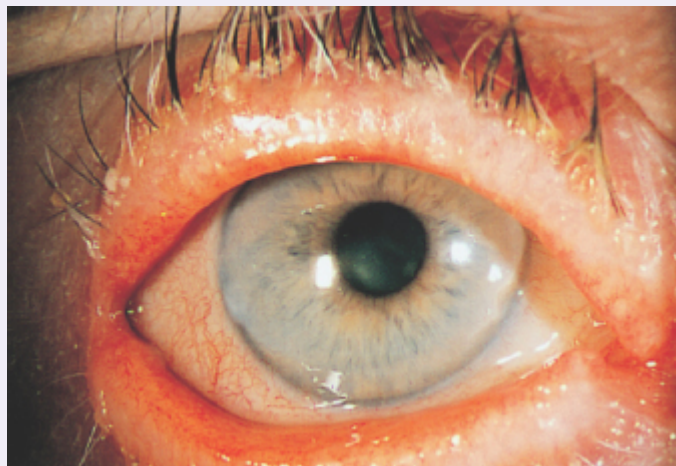

Blepharitis

A chronic inflammation of the eyelids at the base of the hair follicles, often from *S. aureus*. There is also a scaling seborrheic variant.

Source of photos: Tasman W, Jaeger E, eds. *The Wills Eye Hospital Atlas of Clinical Ophthalmology*. 2nd ed. Lippincott Williams & Wilkins; 2001.

Table 12-5. Opacities of the Cornea and Lens



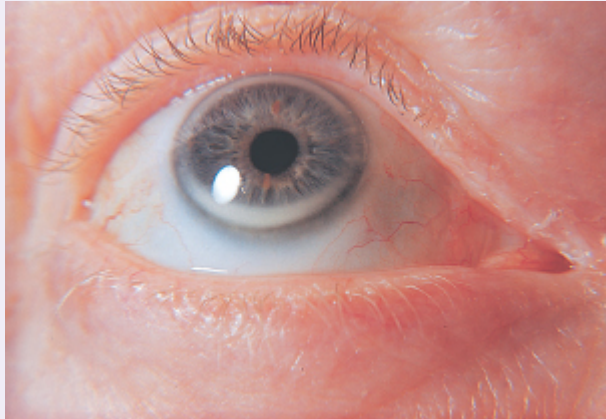

Corneal Arcus. A thin grayish-white arc or circle not quite at the edge of the cornea. Accompanies normal aging but also seen in younger adults, especially African Americans. In young adults, suggests possible hyperlipoproteinemia. Usually benign.

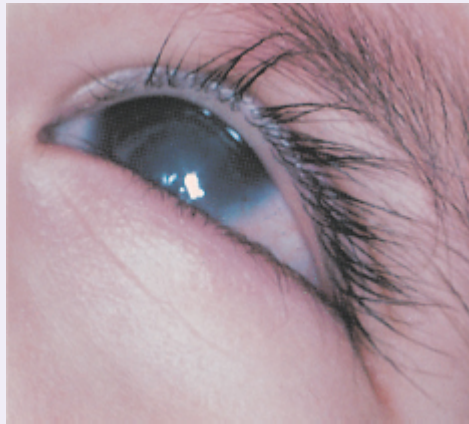

Corneal Scar. A superficial grayish-white opacity in the cornea, secondary to an old injury or to inflammation. Size and shape are variable. Do not confuse with the opaque lens of a cataract, visible on a deeper plane and only through the pupil.



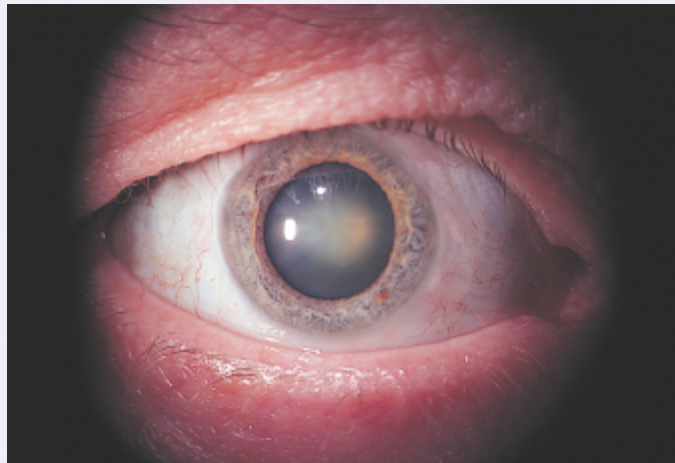

Cataracts. Opacity of the lenses visible through the pupil. Risk factors are older age, smoking, diabetes, corticosteroid use.

Nuclear Cataract. A nuclear cataract looks gray when seen by a flashlight. If the pupil is widely dilated, the gray opacity is surrounded by a black rim.



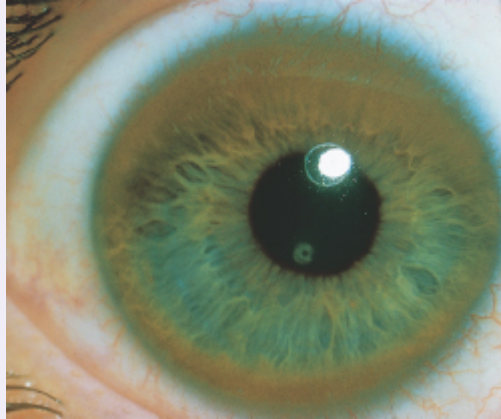

Kayser–Fleischer Ring. A golden to red brown ring, sometimes shading to green or blue, from copper deposition in the periphery of the cornea found in Wilson disease. Due to a rare autosomal recessive mutation of the ATO7B gene on chromosome 13 causing abnormal copper transport, reduced biliary copper excretion, and abnormal accumulation of copper in the liver and tissues throughout the body. Patients present with liver disease, renal failure, and neurologic symptoms of tremor, dystonia, and a variety of psychiatric disorders.^{15,16}



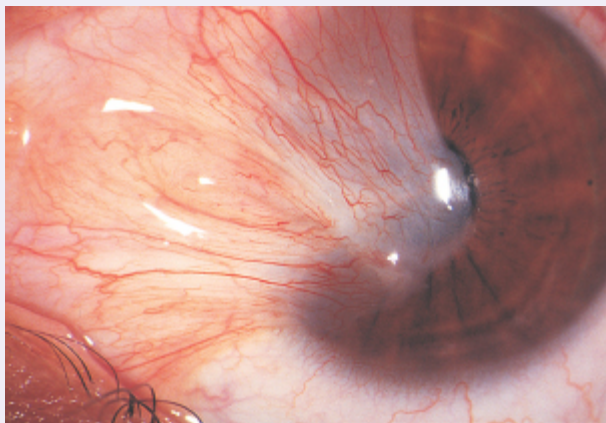

Pterygium. A triangular thickening of the bulbar conjunctiva that grows slowly across the outer surface of the cornea, usually from the nasal side. Reddening and irritation may occur. May interfere with vision as it encroaches on the pupil.



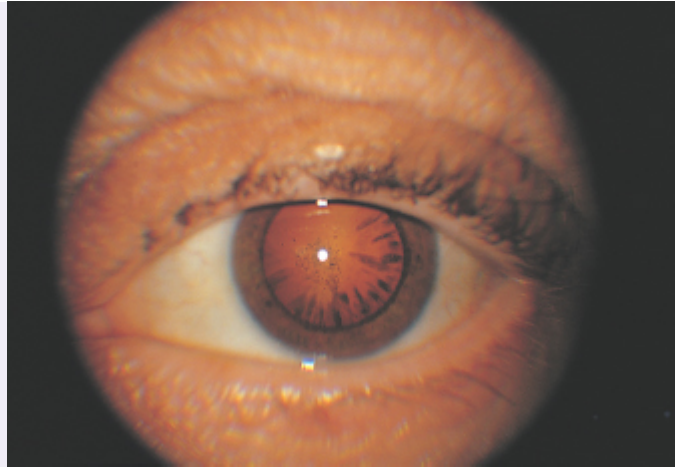

Peripheral Cataract. Produces spoke-like shadows that point—gray against black, as seen with a flashlight, or black against red with an ophthalmoscope. A dilated pupil, as shown here, facilitates this observation.

Table 12-6. Pupillary Abnormalities

Unequal Pupils (Anisocoria)—Anisocoria represents a defect in the constriction or dilatation of one pupil. Constriction to light and near effort is mediated by parasympathetic pathways, and pupillary dilatation by sympathetic pathways. **The light reaction in bright and dim light identifies the abnormal pupil. When anisocoria is greater in bright light than in dim light, the larger pupil cannot constrict properly.** Causes include blunt trauma to the eye, open-angle glaucoma (p. 381), and impaired parasympathetic innervation to the iris, as in tonic pupil and oculomotor nerve (CN III) paralysis. **When anisocoria is greater in dim light, the smaller pupil cannot dilate properly, as in Horner syndrome, caused by an interruption of the sympathetic innervation.** Assessing the near reaction is also important in determining the cause. See also [Table 24-12](#), Pupils in Comatose Patients, p. 928.



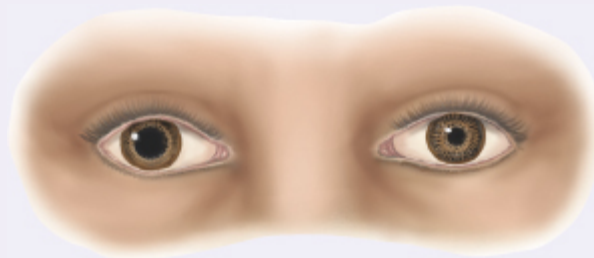

Tonic Pupil (Adie Pupil). Pupil is large (dilated), regular, and usually unilateral. Reaction to light is severely reduced and slowed, or even absent. Constriction during the near vision is present, although very slow (tonic). These changes reflect parasympathetic denervation. Slow accommodation causes blurred vision.



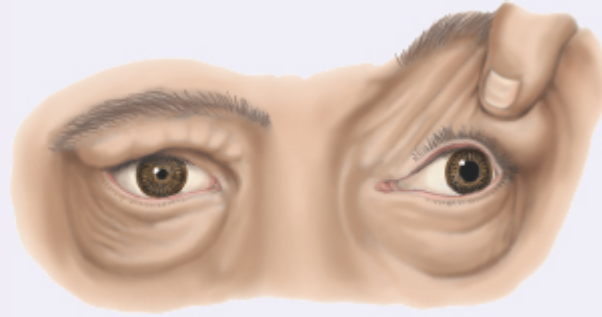

Oculomotor Nerve (CN III) Paralysis. The pupil is large and fixed to light and near effort. Ptosis of the upper eyelid (due to impaired CN III innervation of the levator palpebrae muscle) and lateral deviation of the eye downward and outward are almost always present.



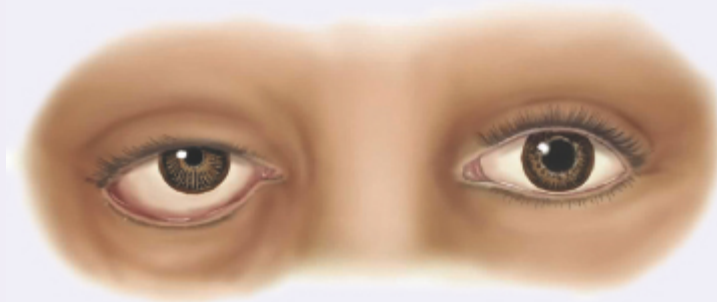

Horner Syndrome. The affected pupil is small, unilateral, reacts briskly to light and near effort, but dilates slowly, especially in dim light. Anisocoria is >1 mm, with ipsilateral ptosis of the eyelid and often loss of sweating on the forehead. These findings reflect the classic triad of Horner syndrome—miosis, ptosis and anhidrosis, due to a lesion in the sympathetic pathways anywhere from the hypothalamus through the brachial plexus and cervical ganglia into the sympathetic fibers of the eye. Causes include ipsilateral brainstem lesions, neck and chest tumors affecting the ipsilateral sympathetic ganglia, orbital trauma, or migraines.¹⁸ In congenital Horner syndrome, the involved iris is lighter in color than its fellow (heterochromia).



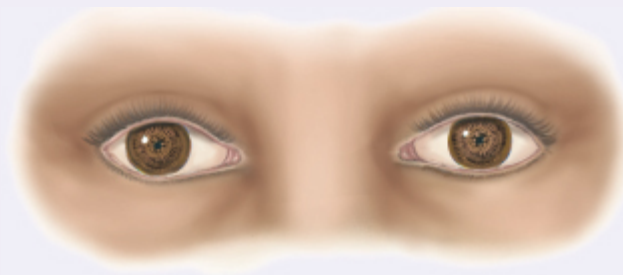

Small, Irregular Pupils (Argyll Robertson Pupils). The pupils are small, irregular and usually bilateral. They constrict with near vision and dilate with far vision (a normal near reaction) but do not react to light, seen in neurosyphilis and rarely in diabetes.

Equal Pupils and One Blind Eye. Unilateral blindness does not cause anisocoria as long as the sympathetic and parasympathetic innervation to both irises is normal. A light directed into the seeing eye produces a direct reaction in that eye and a consensual reaction in the blind eye. A light directed into the blind eye, however, causes no response in either eye.

Table 12-7. Dysconjugate Gaze

There are a number of abnormal patterns of gaze related to developmental disorders and cranial nerve abnormalities.

Developmental Disorders

Developmental dysconjugate gaze is caused by an imbalance in ocular muscle tone. This imbalance has many causes, may be hereditary, and usually appears in early childhood. These gaze deviations are classified according to direction:

Esotropia



Exotropia

Disorders of Cranial Nerves

New onset of dysconjugate gaze in adults usually results from cranial nerve injuries, lesions, or abnormalities from causes such as trauma, multiple sclerosis, syphilis, and others.

A Left Cranial Nerve VI Paralysis

LOOKING TO THE RIGHT



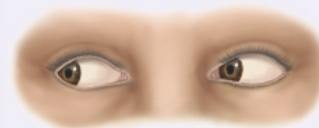

Eyes are conjugate.

Cover–Uncover Test

A cover–uncover test may be helpful. Here is what you would see in the right monocular esotropia illustrated above.

LOOKING STRAIGHT AHEAD



Corneal reflections are asymmetric.

COVER



The right eye moves outward to fix on the light.
(The left eye is not seen but moves inward to the same degree.)

UNCOVER



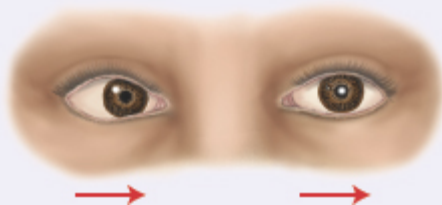

The left eye moves outward to fix on the light. The right eye deviates inward again.



Esotropia appears.

LOOKING TO THE RIGHT



Esotropia is maximum.

A Left Cranial Nerve IV Paralysis

LOOKING DOWN AND TO THE RIGHT



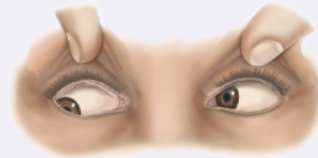

The left eye cannot look down when turned inward. Deviation is maximum in this direction.

A Left Cranial Nerve III Paralysis

LOOKING STRAIGHT AHEAD



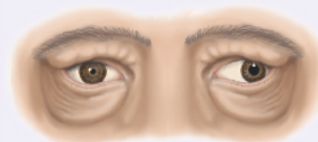

The eye is pulled outward by action of the CN VI. Upward, downward, and inward movements are impaired or lost. Ptosis and pupillary dilation may be associated.

Table 12-8. Normal Variations of the Optic Disc

Physiologic Cupping



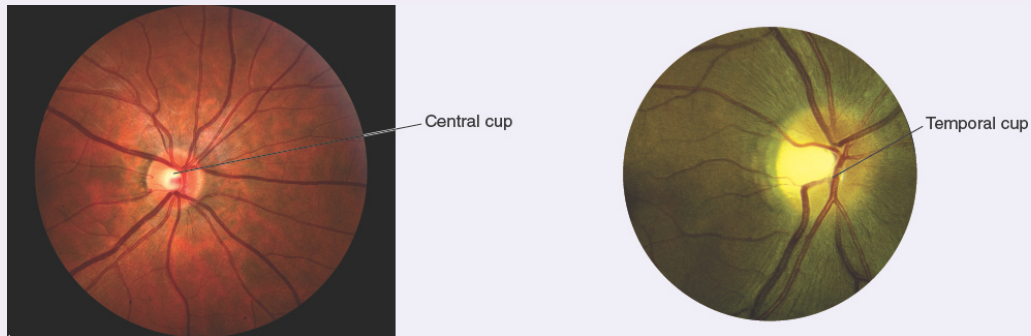

The physiologic cup is a small whitish depression in the optic disc, the entry point for the retinal vessels. Although sometimes absent, the cup is usually visible either centrally or toward the temporal side of the disc. Grayish spots are often seen at its base.

Medullated Nerve Fibers



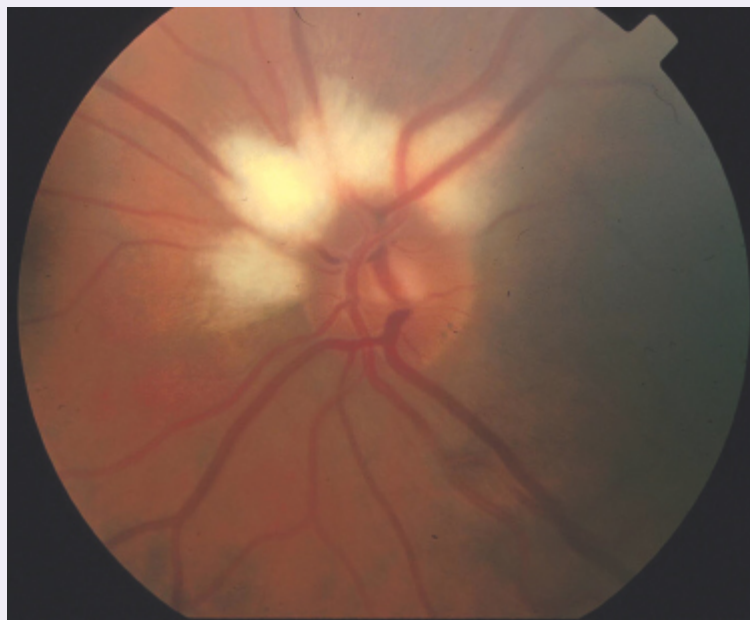

Medullated or myelinated nerve fibers are a much less common but dramatic finding. Appearing as irregular white patches with feathered margins, they obscure the disc edge and retinal vessels. They have no pathologic significance.

Table 12-9. Abnormalities of the Optic Disc

Normal



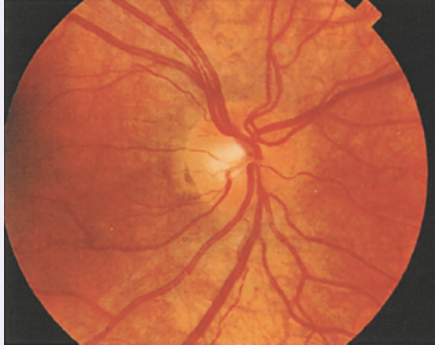

Process

Tiny disc vessels give normal color to the disc.

Appearance

Color yellowish orange to creamy pink

Disc vessels tiny

Disc margins sharp (except perhaps nasally)

The physiologic cup is located centrally or somewhat temporally. It may be conspicuous or absent. Its diameter from side to side is usually less than half that of the disc.

Glaucomatous Cupping

Papilledema



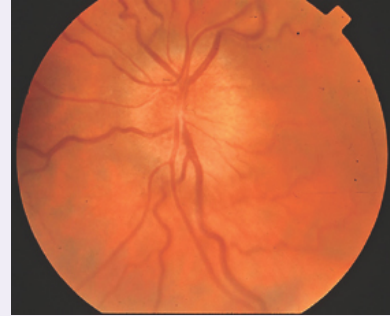

Process

Elevated intracranial pressure causes intra-axonal edema along the optic nerve, leading to engorgement and swelling of the optic disc.

Appearance

Color pink, hyperemic

Often with loss of venous pulsations

Disc vessels more visible, more numerous, curve over the borders of the disc

Disc swollen with margins blurred

The physiologic cup is not visible

Seen in intracranial mass, lesion, or hemorrhage, meningitis

Optic Atrophy





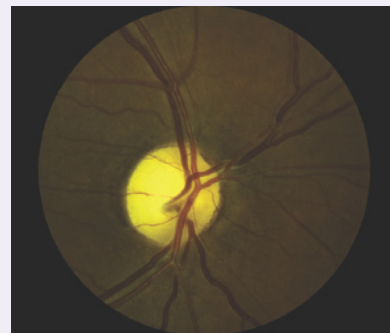

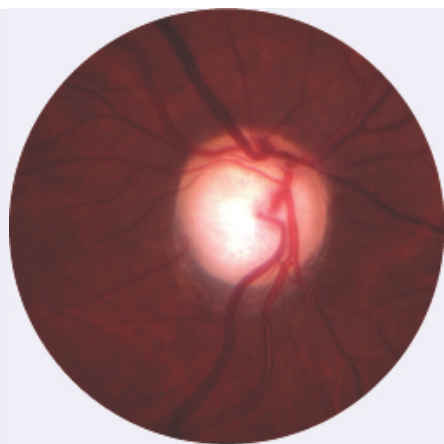

Process

Increased intraocular pressure within the eye leads to increased cupping (backward depression of the disc) and atrophy. The base of the enlarged cup is pale.

Appearance

Death of optic nerve fibers leads to loss of the tiny disc vessels.

Process

The physiologic cup is enlarged, occupying more than half of the disc's diameter, at times extending to the edge of the disc. Retinal vessels sink in and under the cup, and may be displaced nasally.

Appearance

Color white

Tiny disc vessels absent

Seen in optic neuritis, multiple sclerosis, temporal arteritis

Sources of photos for *Normal*—Tasman W, Jaeger E, eds. *The Wills Eye Hospital Atlas of Clinical Ophthalmology*. 2nd ed. Lippincott Williams & Wilkins; 2001; *Papilledema, Glaucomatous Cupping, Optic Atrophy*—Courtesy of Kenn Freedman, MD.

Table 12-10. Retinal Arteries and Arteriovenous Crossings: Normal and Hypertensive

Normal Retinal Artery and Arteriovenous (AV) Crossing



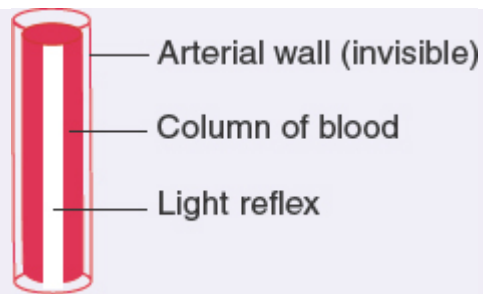

The normal arterial wall is transparent; usually only the column of blood is visible. The normal light reflex is narrow—about one-fourth the diameter of the blood column. Because the arterial wall is transparent, a vein crossing beneath the artery appears right up to the column of blood on either side.



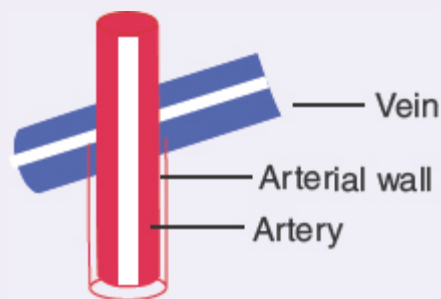

Retinal Arteries in Hypertension



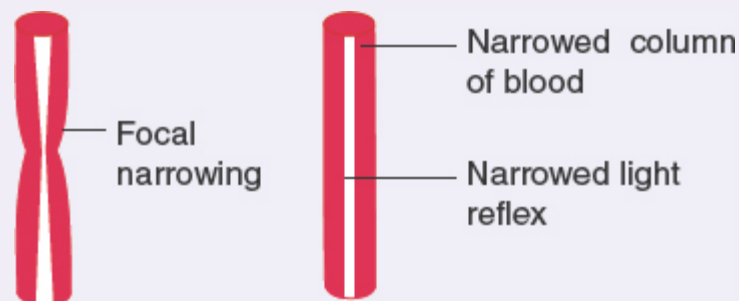

In hypertension, increased pressure damages the vascular endothelium, leading to deposition of plasma macromolecules and thickening of the arterial wall, causing focal or generalized narrowing of the lumen and the light reflex.

Copper Wiring



Sometimes the arteries, especially those close to the disc, become full and somewhat tortuous and develop an increased light reflex with a bright coppery luster, called copper wiring.

Silver Wiring



Occasionally the wall of a narrowed artery becomes opaque so there is no visible blood, called silver wiring.

AV Crossing

When the arterial walls lose their transparency, changes appear in the arteriovenous crossings. Decreased transparency of the retina probably also contributes to the first two changes shown below.

Concealment or AV Nicking. The vein appears to stop abruptly on either side of the artery.

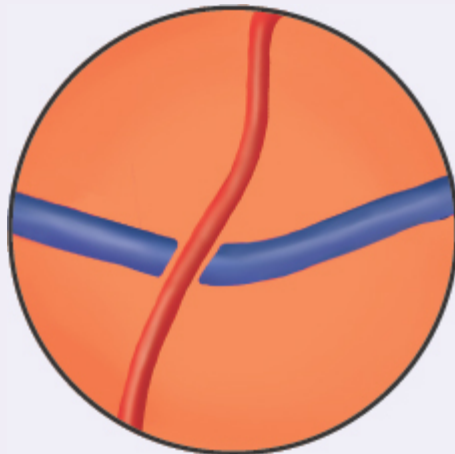

Table 12-11. Red Spots and Streaks in the Fundi



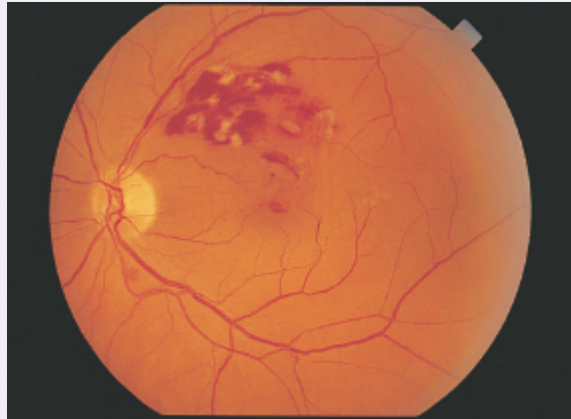

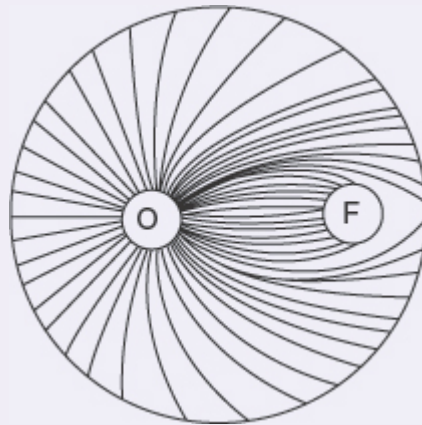

Superficial Retinal Hemorrhages. Small, linear, flame-shaped, red streaks in the fundi, shaped by the superficial bundles of nerve fibers that radiate from the optic disc in the pattern illustrated (O = optic disc; F = fovea). Sometimes the hemorrhages occur in clusters and look like a larger hemorrhage but can be identified by the linear streaking at the edges. These hemorrhages are seen in severe hypertension, papilledema, and occlusion of the retinal vein, among other conditions. An occasional superficial hemorrhage has a white center consisting of fibrin, which has many causes.



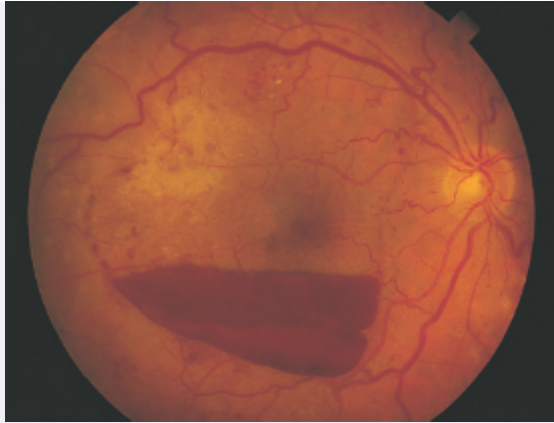

Preretinal Hemorrhage. Develops when blood escapes into the potential space between the retina and vitreous. This hemorrhage is typically larger than retinal hemorrhages. Because it is anterior to the retina, it obscures any underlying retinal vessels. In an erect patient, red cells settle, creating a horizontal line of demarcation between plasma above and cells below. Causes include a sudden increase in intracranial pressure.



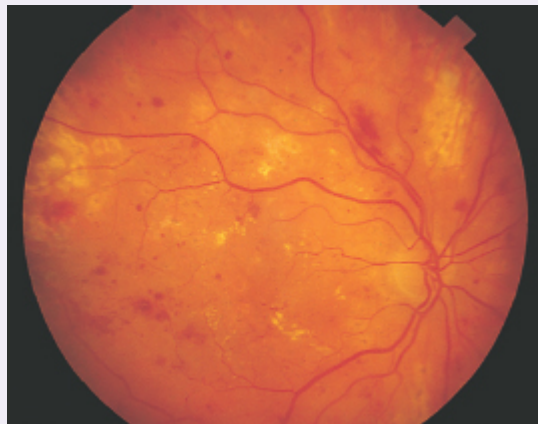

Deep Retinal Hemorrhages. Small, rounded, slightly irregular red spots that are sometimes called dot or blot hemorrhages. They occur in a deeper layer of the retina than flame-shaped hemorrhages. Diabetes is a common cause.



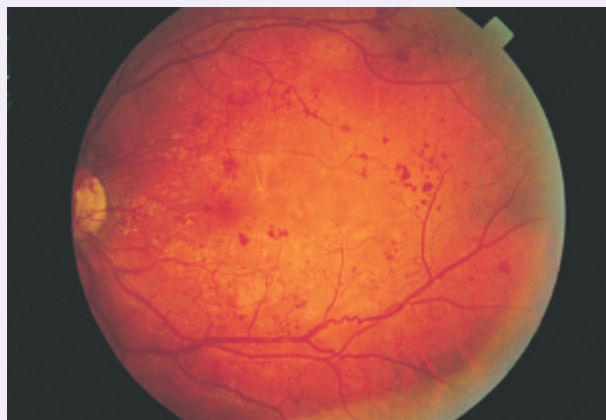

Microaneurysms. Tiny, round, red spots commonly seen in and around the macular area. They are minute dilatations of very small retinal vessels; the vascular connections are too small to be seen with an ophthalmoscope. A hallmark of diabetic retinopathy.



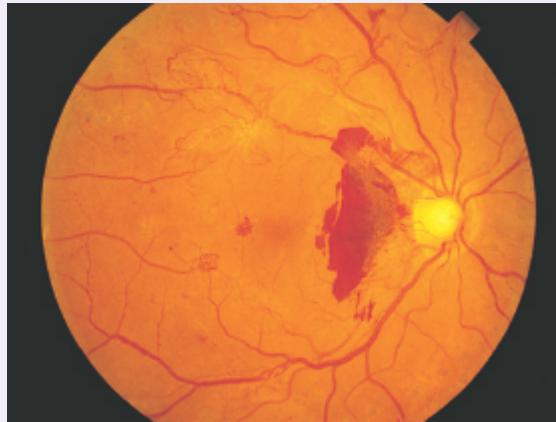

Neovascularization. Refers to the formation of new blood vessels. They are more numerous, more tortuous, and narrower than neighboring blood vessels in the area and form disorderly looking red arcades. A common feature of the proliferative stage of diabetic retinopathy. The vessels may grow into the vitreous, where retinal detachment or hemorrhage may cause loss of vision.

Source of photos: Tasman W, Jaeger E, eds. *The Wills Eye Hospital Atlas of Clinical Ophthalmology*. 2nd ed. Lippincott Williams & Wilkins; 2001.

Table 12-12. Light-Colored Spots in the Fundi



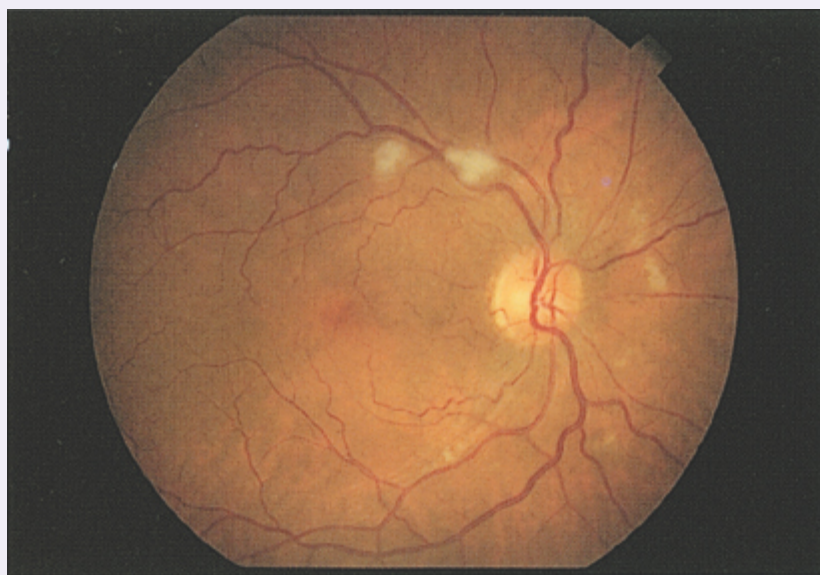

Soft Exudates: Cotton-Wool Spots

Cotton-wool spots are white or grayish, ovoid lesions with irregular “soft” borders. They are moderate in size but usually smaller than the disc. They result from extruded axoplasm from retinal ganglion cells caused by microinfarcts of the retinal nerve fiber layer. Seen in hypertension, diabetes, HIV and other viruses, and numerous other conditions.



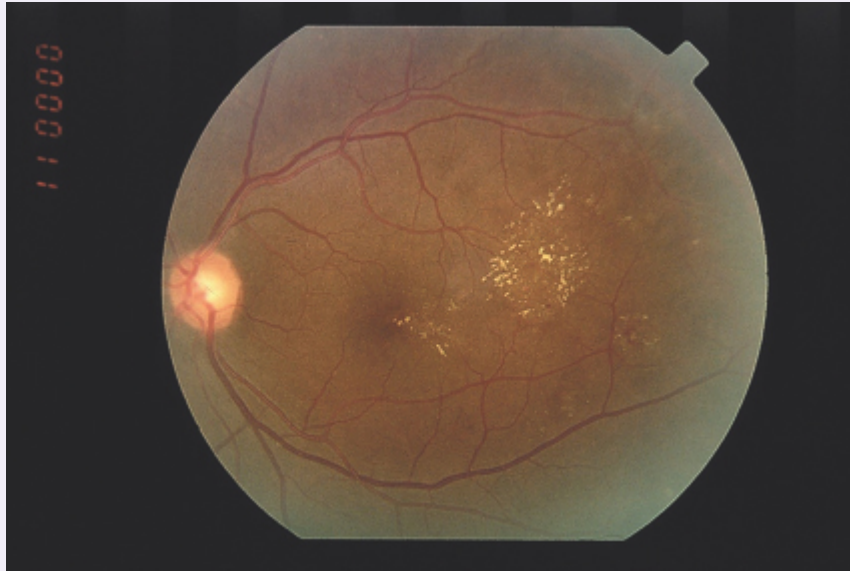

Hard Exudates

Hard exudates are creamy or yellowish, often bright, lesions with well-defined “hard” borders. They are small and round but may coalesce into larger irregular spots. They often occur in clusters or in circular, linear, or star-shaped patterns. They are lipid residues of serous leakage from damaged capillaries. Causes include diabetes and vascular dysplasias.



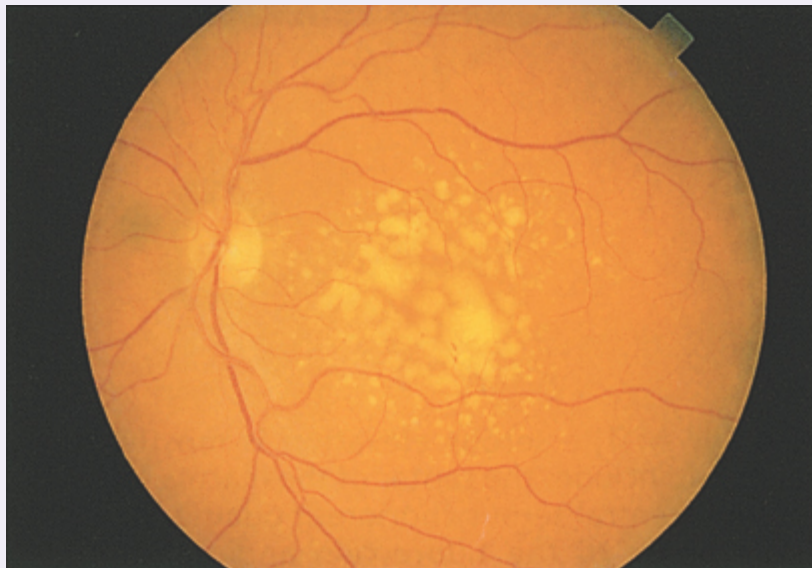

Drusen

Drusen are yellowish round spots that vary from tiny to small. The edges may be soft, as here, or hard (p. 377). They are haphazardly distributed but may concentrate at the posterior pole between the optic disc and the macula. Drusen consist of dead retinal pigment epithelial cells. Seen in normal aging and age-related macular degeneration.



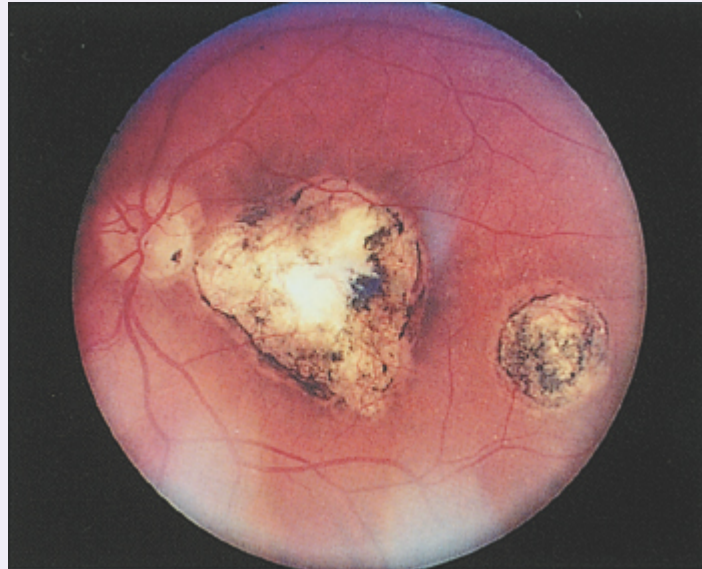

Healed Chorioretinitis

Here inflammation has destroyed the superficial tissues to reveal a well-defined, irregular patch of white sclera marked with dark pigment. Size varies from small to very large. Toxoplasmosis is illustrated. Multiple, small, somewhat similar-looking areas may be due to laser treatments. Here there is also a temporal scar near the macula.

Source of photos: *Cotton-Wool Patches, Drusen, Healed Chorioretinitis*—Tasman W, Jaeger E, eds. *The Wills Eye Hospital Atlas of Clinical Ophthalmology*. 2nd ed. Lippincott Williams & Wilkins; 2001; *Hard Exudates*—Courtesy of Kenn Freedman, MD. American Academy of Ophthalmology. Optic fundus signs. At <http://www.aao.org/theeyeshaveit/optic-fundus/index.cfm>. Accessed March 23, 2015.

REFERENCES

1. Shingleton BJ, O'Donoghue MW. Blurred vision. *N Engl J Med*. 2000;343(8):556–562.
2. Patel K, Patel S. Angle-closure glaucoma. *Dis Mon*. 2014;60(6):254–262.
3. Hollands H, Johnson D, Hollands S, et al. Do findings on routine examination identify patients at risk for primary open-angle glaucoma? The rational clinical examination systematic review. *JAMA*. 2013;309(19):2035.
4. Graves J, Balcer LJ. Eye disorders in patients with multiple sclerosis: natural history and management. *Clin Ophthalmol*. 2010;4:1409–1422.
5. Dooley MC, Foroozan R. Optic neuritis. *J Ophthalmic Vis Res*. 2010;5(3):182–187.

6. Balcer LJ. Clinical practice. Optic neuritis. *N Engl J Med*. 2006;354(12):1273–1280.
7. Noble J, Chaudhary V. Age-related macular degeneration. *CMAJ*. 2010;182(16):1759.
8. Hollands H, Johnson D, Brox AC, et al. Acute-onset floaters and flashes: is this patient at risk for retinal detachment? *JAMA*. 2009;302(20):2243–2249.
9. Meltzer DI. Painless red eye. *Am Fam Physician*. 2013;88(8):533–534.
10. Singh M, Sanborn A. Painful red eye. *Am Fam Physician*. 2013;87(2):127–128.
11. Harper RA. *Basic Ophthalmology*. 9th ed. San Francisco, CA: American Academy of Ophthalmology; 2010.
12. Goodwin D. Homonymous hemianopia: challenges and solutions. *Clin Ophthalmol*. 2014;8:1919–1927.
13. Antonetti DA, Klein R, Gardner TW. Diabetic retinopathy. *N Engl J Med*. 2012;366:1227–1239.
14. Bartalena L, Tanda LM. Clinical Practice. Graves' ophthalmopathy. *N Engl J Med*. 2009;360(10):994–1001.
15. Birkholz ES, Oetting TA. Kayser-Fleischer Ring: A systems based review of the ophthalmologist's role in the diagnosis of Wilson's disease. 2009. Available at <http://webeye.ophth.uiowa.edu/eyeforum/cases/97-kayser-fleischer-ring-wilsons-disease.htm>. Accessed March 29, 2015.
16. Sullivan CA, Chopdar A, Shun-Shin GA. Dense Kayser-Fleischer ring in asymptomatic Wilson's disease (hepatolenticular degeneration). *Br J Ophthalmol*. 2002;86(1):114.
17. McGee S. *Evidence Based Physical Diagnosis*. 3rd ed. St. Louis, MO: Elsevier; 2012:161.
18. McGee S. *Evidence Based Physical Diagnosis*. 3rd ed. St. Louis, MO: Elsevier; 2012:163.
19. Morgan WH, Lind CR, Kain S. Retinal vein pulsation is in phase with intracranial pressure and not intraocular pressure. *Invest Ophthalmol Vis Sci*. 2012;53(8):4676–4681.
20. Jacks AS, Miller NR. Spontaneous retinal venous pulsation: aetiology and significance. *J Neurol Neurosurg Psychiatry*. 2004;74(1):7–9.
21. Bahn RS. Mechanisms of disease: Graves' ophthalmopathy. *N Engl J Med*. 2010;362(8):726–738.
22. Phelps PO, Williams K. Thyroid eye disease for the primary care physician. *Dis Mon*. 2014;60(6):292–298.
23. Centers for Disease Control and Prevention. Common Eye Disorders. 2015. Available from <https://www.cdc.gov/visionhealth/basics/ced/index.html>. Accessed July 14, 2018.
24. Varma R, Vajaranant TS, Burkemper B, et al. Visual impairment and blindness in adults in the United States: demographic and geographic variations from 2015 to 2050. *JAMA Ophthalmol*. 2016;134(7):802–809.
25. Centers for Disease Control and Prevention. The Burden of Visual Loss. 2017. Available from <https://www.cdc.gov/visionhealth/risk/burden.htm>. Accessed July 14, 2018.
26. Vitale S, Cotch MF, Sperduto RD. Prevalence of visual impairment in the United States. *JAMA*. 2006;295(18):2158–2163.
27. US Preventive Services Task Force (USPSTF), Siu AL, Bibbins-Domingo K, et al. Screening for impaired visual acuity in older adults: U.S. Preventive Services Task Force Recommendation Statement. *JAMA*. 2016;315(9):908–914.

28. American Academy of Ophthalmology Preferred Practice Patterns Committee. Preferred Practice Pattern®. Comprehensive Adult Medical Eye Exam. 2015. Available from <https://www.aao.org/preferred-practice-pattern/comprehensive-adult-medical-eye-evaluation-2015>. Accessed July 14, 2018.
29. Vajaranant TS, Wu S, Torres M, et al. The changing face of primary open-angle glaucoma in the United States: demographic and geographic changes from 2011 to 2050. *Am J Ophthalmol*. 2012;154(2):303–314.
30. Moyer VA; U.S. Preventive Services Task Force. Screening for glaucoma: U.S. Preventive Services Task Force Recommendation Statement. *Ann Intern Med*. 2013;159(7):484–489.
31. American Academy of Ophthalmology. Screening for Diabetic Retinopathy 2014—Information Statement. 2006. Updated October 2014. Available at <http://one.aao.org/clinical-statement/screening-diabetic-retinopathy-june-2012>. Accessed March 23, 2015.
32. Roberts JE. Ultraviolet radiation as a risk factor for cataract and macular degeneration. *Eye Contact Lens*. 2011;37(4):246–249.

CHAPTER 13

Ears and Nose

The Bates' suite offers these additional resources to enhance learning and facilitate understanding of this chapter:

- *Bates' Pocket Guide to Physical Examination and History Taking*, 9th edition
- *Bates' Visual Guide to Physical Examination* (Vol. 7: Head, Eyes, and Ears, Vol. 8: Nose, Mouth, and Neck)
- thePoint online resources, for students and instructors:
<http://thepoint.lww.com>

ANATOMY AND PHYSIOLOGY

Ear

The ear has three compartments: the external ear, the middle ear, and the inner ear.

External Ear.

The *external ear* comprises the auricle and ear canal. The *auricle* consists chiefly of cartilage covered by skin and has a firm elastic consistency. Its prominent curved outer ridge is the *helix*. Parallel and anterior to the helix is another curved prominence, the *antihelix*. Inferiorly is the fleshy projection of the earlobe, or *lobule*. The ear canal opens behind the *tragus*, a nodular protrusion that points backward over the entrance to the canal (Fig. 13-1).

The ear canal is approximately 24 mm long, starting laterally at the external auditory meatus and traveling inward to end at the eardrum. It has an S shape and travels anteriorly and inferiorly as it moves medially toward the

eardrum. Cartilage encases its outer one-third. This segment is covered by hair-bearing skin and contains glands that produce *cerumen* (wax). The inner two-thirds of the canal are surrounded by bone and lined by thin, hairless skin. Pressure on this inner two-thirds of the canal area causes pain—a point to remember during your examination. At the end of the ear canal lies the lateral *tympanic membrane*, or eardrum, marking the medial limit of the external ear. The external ear captures sound waves for transmission into the middle and inner ear (Fig. 13-2).

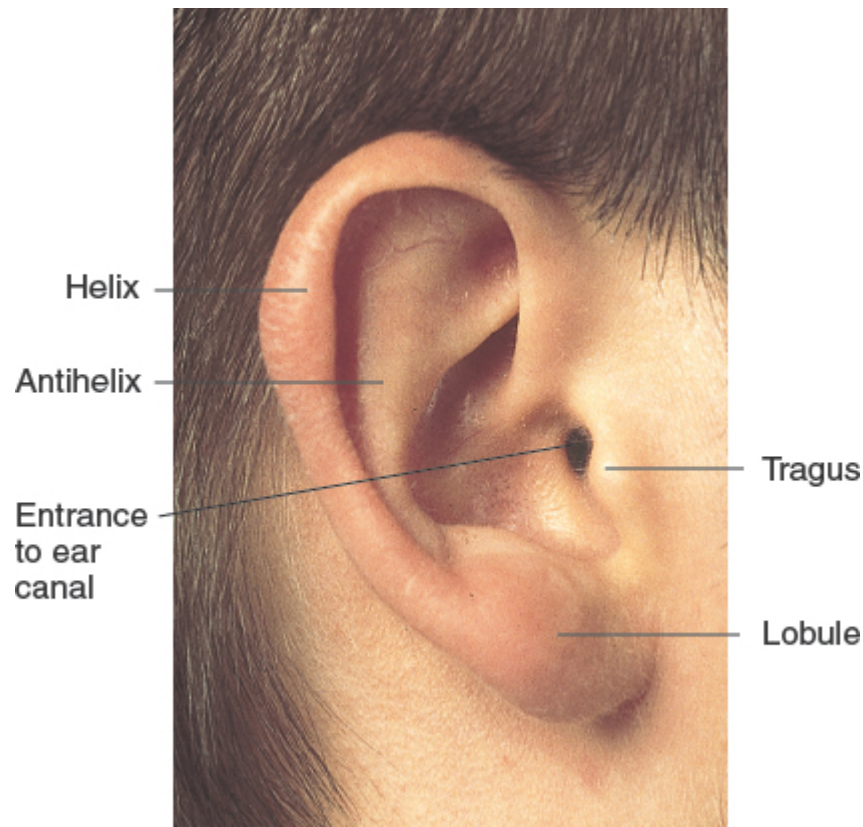

FIGURE 13-1. Anatomy of the external ear.

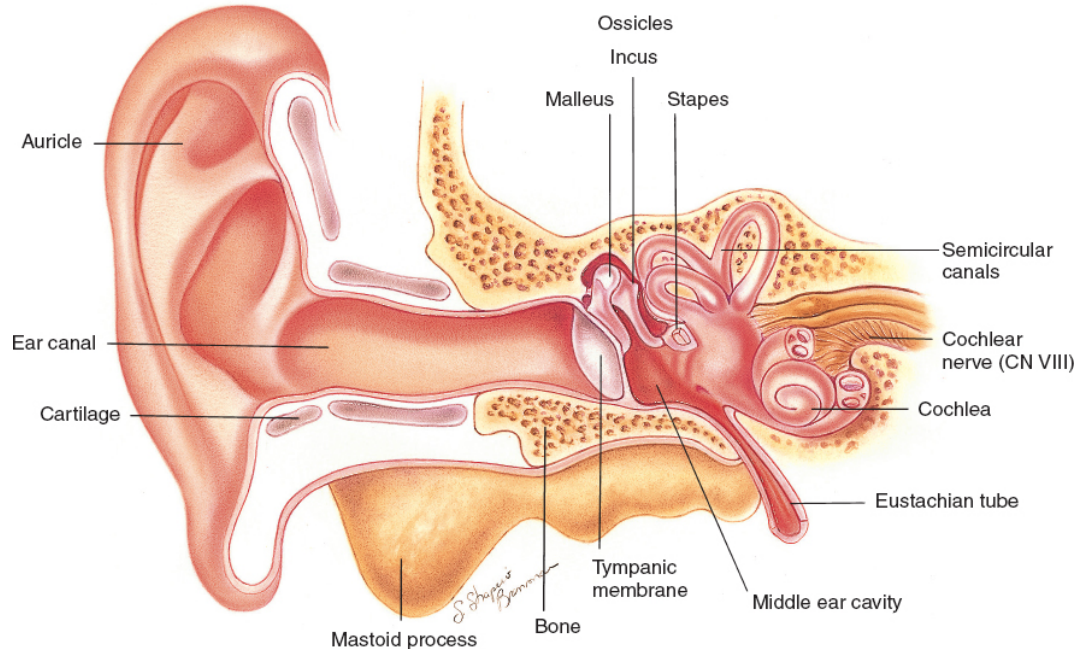

FIGURE 13-2. Anatomy of the external, middle, and inner ear.

Behind and below the ear canal is the mastoid portion of the temporal bone. The lowest portion of this bone, the *mastoid process*, is palpable behind the lobule.

Middle Ear.

In the air-filled middle ear, there are three *ossicles*—the *malleus*, *incus*, and *stapes*—which are tiny bones that function to transform sound vibrations from the external ear into mechanical waves that then travel through the inner ear.

Two of the ossicles, the malleus and the incus, are visible through the tympanic membrane and are angled obliquely. The ossicles are attached to the center of the tympanic membrane by the *malleus* (Fig. 13-3). Find the *handle* and the *short process* of the malleus, the two chief landmarks. From the *umbo*, where the eardrum meets the tip of the malleus, a light reflection called the *cone of light* fans downward and anteriorly. Above the short process lies a small portion of the eardrum called the *pars flaccida*. The remainder of the drum is the *pars tensa*. Anterior and posterior malleolar folds, which extend obliquely upward from the short process of the malleus, separate the *pars flaccida* from the *pars tensa*, but are usually invisible unless

the eardrum is retracted. A second ossicle, the *incus*, can sometimes be seen through the drum in the area posterior and superior to the umbo.

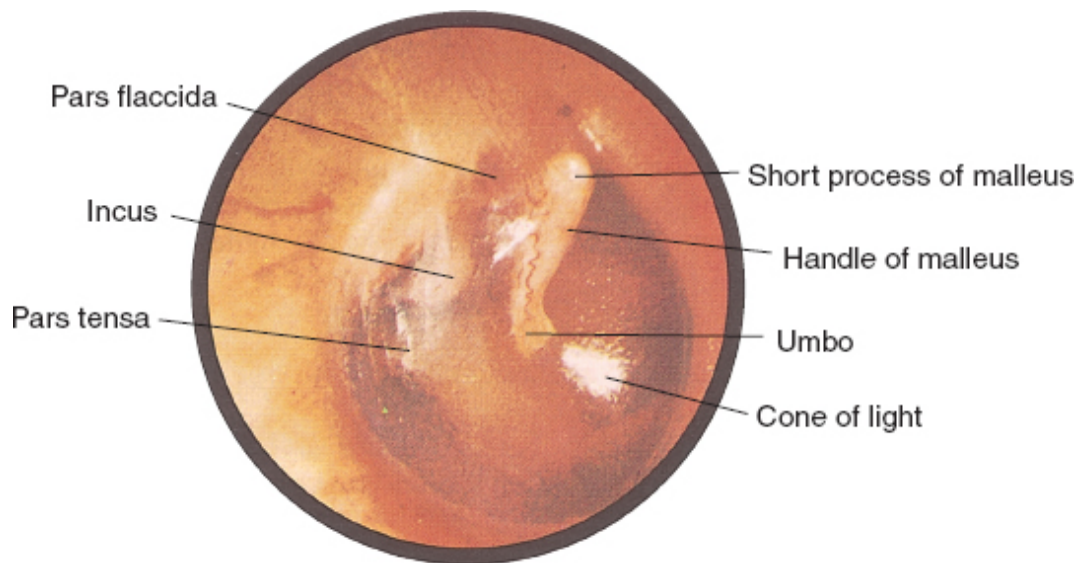

FIGURE 13-3. Right tympanic membrane.

The middle ear connects to the nasopharynx via the proximal end of the eustachian tube. The *eustachian tube* acts to ventilate the middle ear space and allows for pressure regulation between the middle ear and surrounding environment. It also functions to drain mucus from the middle ear into the nasopharynx.

Inner Ear.

The inner ear includes the cochlea; the semicircular canals; the otolith organs housed in the *vestibule*; and the distal end of the auditory nerve, also known as the *vestibulocochlear nerve*, or *CN VIII*. The *cochlea* is dedicated to hearing, whereas the *semicircular canals* and *otolith organs* are dedicated to balance. Together these three structures form the *labyrinth*. The stapes bone in the middle ear connects to the inner ear through the oval window. Movements of the stapes vibrate the *perilymph* (liquid of the inner ear) in the labyrinth, which then causes movement of the *hair cells* and *endolymph* in the ducts of the cochlea. These vibrations are converted in the hair cells of the cochlea into electrical nerve impulses transmitted by the auditory nerve to the brain to be interpreted.

Much of the middle ear and all of the inner ear are inaccessible to direct examination. Assess their condition by testing auditory function.

Hearing Pathways. The first part of the hearing pathway, from the external ear through the middle ear, is known as the *conductive phase*. The second part of the pathway, involving the cochlea and the cochlear branch of CN VIII, is the *sensorineural phase* (Fig. 13-4).

Hearing disorders of the external and middle ear cause *conductive hearing loss*. External ear causes include cerumen impaction, infection (**otitis externa**), trauma, squamous cell carcinoma, and benign bony growths such as **exostosis** or **osteoma**. Middle ear disorders include **otitis media**, congenital conditions, cholesteatomas, otosclerosis, **tympanosclerosis**, tumors, and perforations of the tympanic membrane.

Disorders of the inner ear cause *sensorineural hearing loss* from congenital and hereditary conditions, presbycusis, viral infections such as rubella or cytomegalovirus, Ménière disease, noise exposure, ototoxic drug exposure, and acoustic neuromas.¹

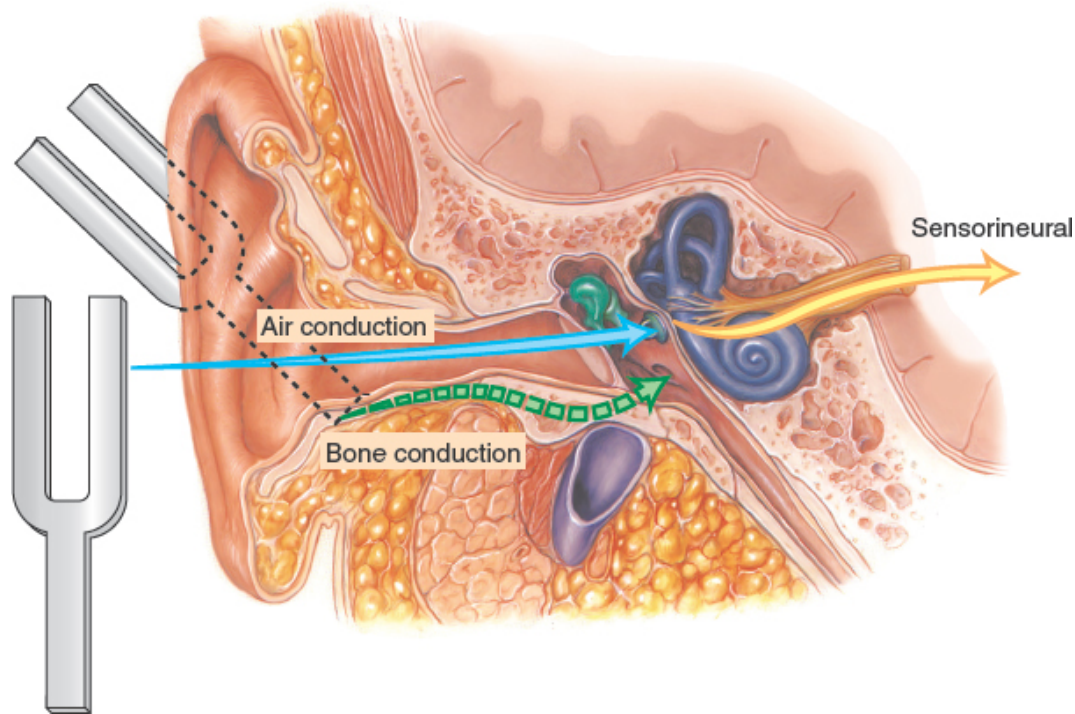

FIGURE 13-4. Hearing pathways.

Air conduction (AC) describes the normal first phase in the hearing pathway, where sound waves travel through the air and are transmitted from the external and middle ear to the cochlea. An alternative pathway, known as *bone conduction* (BC), bypasses the external and middle ear and is used for testing purposes. A vibrating tuning fork, placed on the head, sets the bone of the skull into vibration and stimulates the cochlea directly. **In those with normal hearing, air conduction is more sensitive than bone conduction (AC > BC).**

Equilibrium. The vestibular system senses the position and movements of the head contributing to our overall sense of balance and motion. **The three semicircular canals in the inner ear sense rotational movement, whereas the otolith organs sense linear movement.** Our visual and proprioceptive feedback also contribute to our overall sense of balance.

Nose and Paranasal Sinuses

Approximately the upper third of the nose is supported by bone, and the lower two-thirds by cartilage (Fig. 13-5). Air enters the nasal cavity through

the *anterior naris* on either side, then passes into the widened area known as the *vestibule* and on through the narrow nasal passage to the *nasopharynx*.

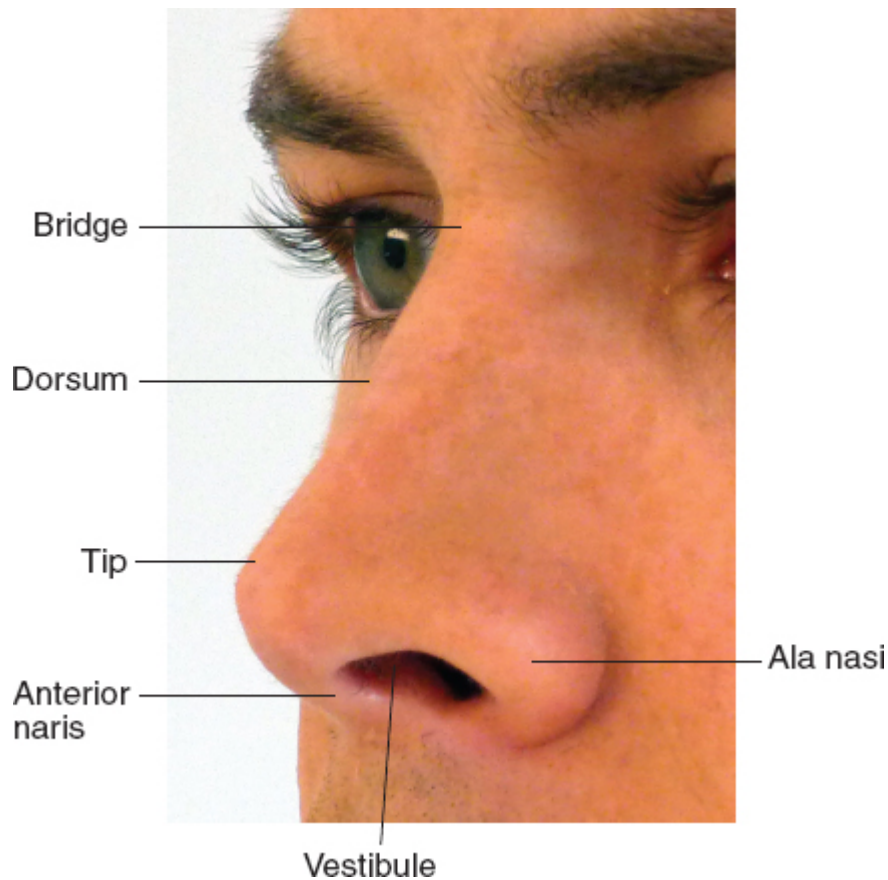

FIGURE 13-5. External anatomy of the nose.

The medial wall of each nasal cavity is formed by the *nasal septum*, which, like the external nose, is supported by both bone and cartilage ([Fig. 13-6](#)). It is covered by a highly vascular *mucous membrane*. The vestibule, unlike the rest of the nasal cavity, is lined with hair-bearing skin, not mucosa.

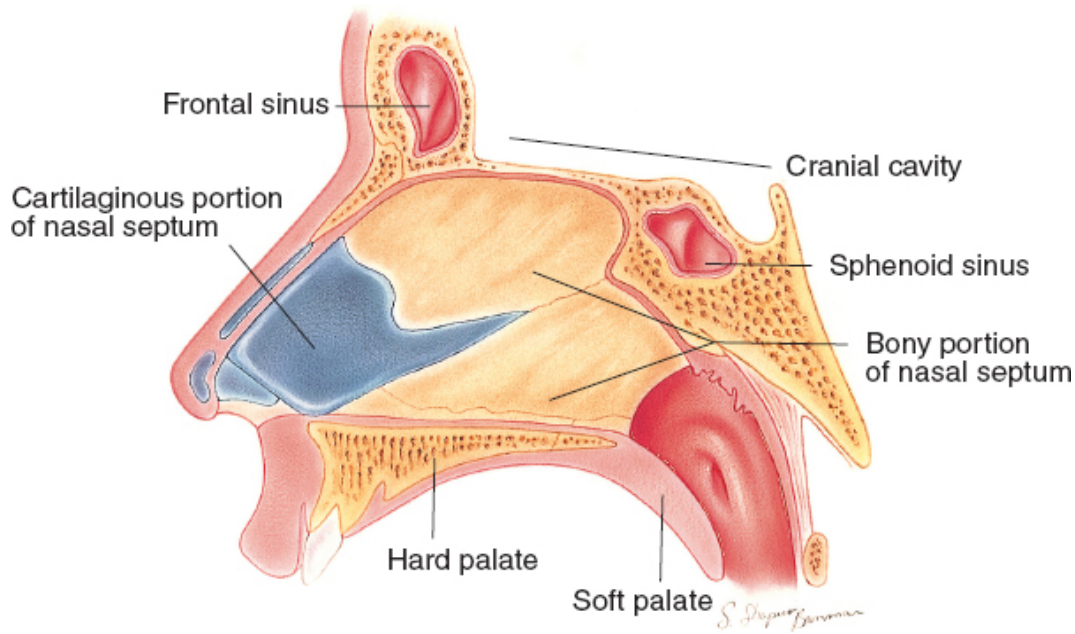

FIGURE 13-6. Medial wall—left nasal cavity (mucosa removed).

Laterally, the anatomy is more complex ([Fig. 13-7](#)). Curving bony structures, the *turbinates*, covered by a highly vascular mucous membrane, protrude into the nasal cavity. Below each turbinate is a groove, or *meatus*, each named according to the turbinate above it—*superior*, *middle*, and *inferior* meatuses. The *nasolacrimal duct* drains into the inferior meatus. Most of the paranasal sinuses drain into the middle meatus. Their openings are not usually visible.

The additional surface area provided by the turbinates and their overlying mucosa aids the nasal cavities in their principal functions: *cleansing*, *humidification*, and *temperature control of inspired air*.

The *paranasal sinuses* consist of four paired air-filled cavities within the bones of the skull: the *maxillary*, *ethmoid*, *frontal*, and *sphenoid sinuses*. Like the nasal cavities into which they drain, they are lined with a mucous membrane. Their locations are diagrammed in [Figure 13-8](#). [Only the frontal and maxillary sinuses are readily accessible on clinical examination \(Fig. 13-9\).](#)

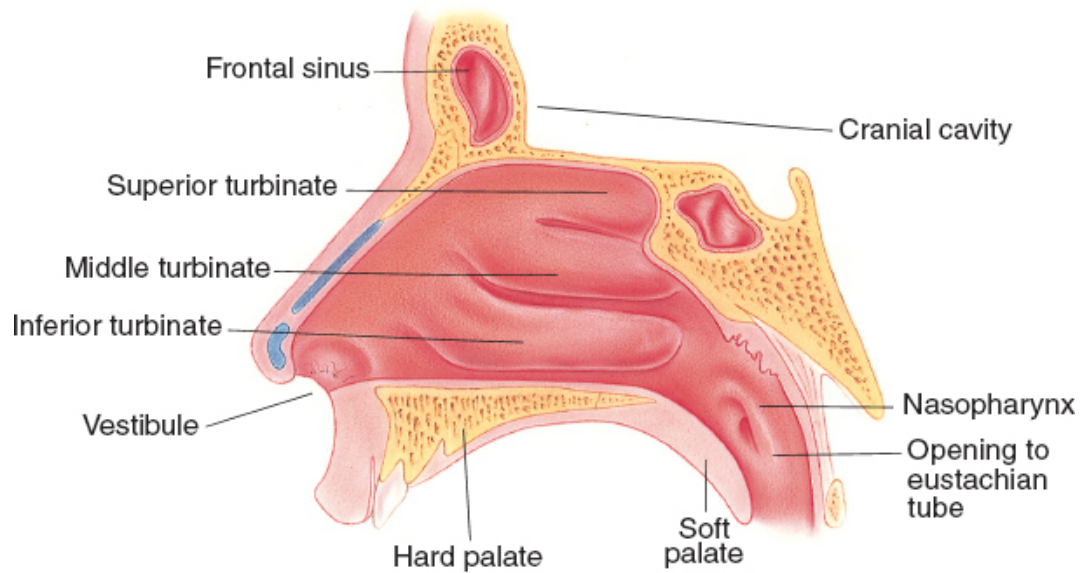

FIGURE 13-7. Lateral wall—right nasal cavity.

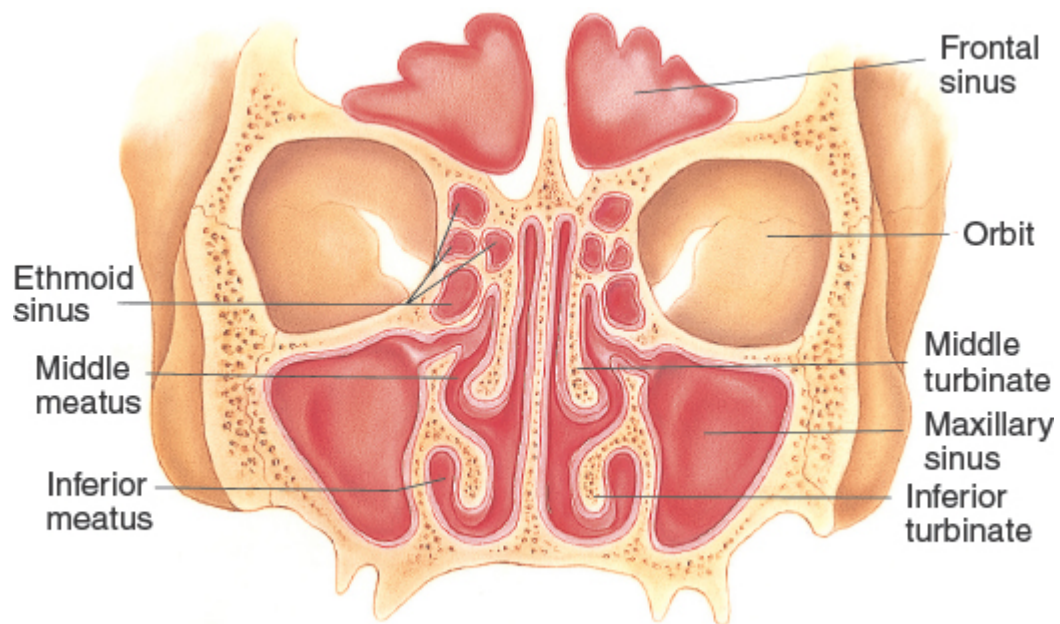

FIGURE 13-8. Cross-section of nasal cavity—anterior view.

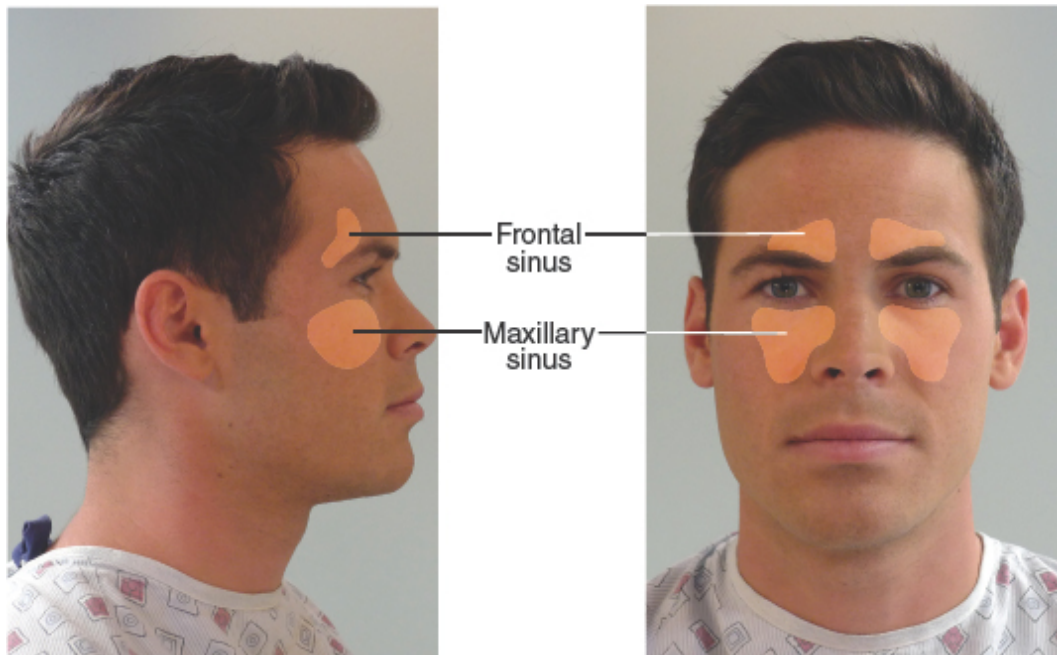

FIGURE 13-9. Frontal and maxillary sinuses.

HEALTH HISTORY: GENERAL APPROACH

Here we will review how to approach the health history interview as it relates to a patient's ears and nose. This approach will be useful in the context of performing the larger HEENT history, as head and symptoms are often interrelated.

When acquiring a patient's ear-related history, potential initial open-ended questions include, "How is your hearing?" and "Have you had any trouble with your ears?" In a comprehensive ear history, you should inquire about hearing loss, ringing in the ears (*tinnitus*), ear drainage (*otorrhea*), ear pain (*otalgia*), and *vertigo*.

For the nose-related history, opening questions include, "Do you have any complaints related to your nose?" Ask questions pertaining to any nosebleed (*epistaxis*), nasal discharge (*rhinorrhea*), nasal obstruction, and postnasal drip.

Common or Concerning Symptoms

- Hearing loss
- Earache and ear discharge
- Ringing in the ears (*tinnitus*)
- Dizziness and vertigo
- Nasal discharge (*rhinorrhea*) and nasal congestion
- Nosebleed (epistaxis)

Hearing Loss

If the patient has noticed hearing loss, does it involve one or both ears? Did it start suddenly or gradually? What are the associated symptoms, if any? It is critical to establish a timeline related to any reported hearing loss. Sudden onset hearing loss, particularly sensorineural hearing loss, without a known cause should be immediately referred to an otolaryngologist. These patients may benefit from urgent medical intervention.

Hearing loss may also be congenital, from single gene mutations.^{2,3}

Distinguish *conductive loss*, which results from problems in the external or middle ear, from *sensorineural loss*, resulting from problems in the inner ear, the cochlear nerve, or its central connections in the brain. People with sensorineural loss have trouble understanding speech, often complaining that others mumble; noisy environments make hearing worse. In conductive loss, noisy environments may help.

Pursue symptoms associated with hearing loss, such as earache or vertigo to help sort out likely causes.

Ask about medications that might affect hearing and about sustained exposure to loud noise.

Medications known to cause permanent hearing loss include aminoglycosides (e.g., gentamicin) and many chemotherapeutic agents (e.g., cisplatin and carboplatin). Temporary damage to

hearing may be caused by aspirin, nonsteroidal anti-inflammatory agents (NSAIDs), quinine, and loop diuretics (e.g., furosemide).

Earache and Ear Discharge

Complaints of earache, or pain in the ear, are especially common. Ask about associated fever, sore throat, cough, and concurrent upper respiratory infection; if present, these heighten the likelihood of ear infection.

Pain occurs in the external canal in *otitis externa* (inflammation of the external ear canal) and deeper within the ear in *otitis media* (infection of the middle ear).⁴ Pain in the ear may also be referred from other structures in the mouth, throat, or neck.

Ask about discharge from the ear, especially if associated with earache or trauma. Wax or debris in the ear is usually normal.

Acute *otitis externa* and acute or chronic *otitis media* with perforation usually present with yellow-green discharge.

Tinnitus

Tinnitus is a perceived sound that has no external stimulus—commonly, a musical ringing or a rushing or roaring noise in one or both ears. Tinnitus may accompany hearing loss and often remains unexplained. Occasionally, popping sounds originate in the temporomandibular joint, or sounds from the vessels in the neck may be audible.

Tinnitus is a common symptom, increasing in frequency with age. When associated with fluctuating hearing loss and vertigo, suspect Ménière disease.⁵

Dizziness and Vertigo

Complaints of *dizziness* and *lightheadedness* are challenging because they are often nonspecific and suggest a diverse set of conditions ranging from vertigo to presyncope, weakness, unsteadiness, and dysequilibrium.

See Table 13-1, Dizziness and Vertigo, p. 413 for distinguishing symptoms and time course.

Clarify by asking the patient to describe how he or she is feeling without using the word “dizzy.” Responses to this question often fall into one of the following categories: a sensation as if the room is spinning or tilting (*vertigo*), the sense that passing out is imminent (*presyncope*), or a sense of unsteadiness as if about to lose balance and fall (*dysequilibrium*). The question, “Do your symptoms get worse when you move your head (positional)?” may also be helpful.

Vertigo is the sensation of true rotational movement of the patient or the surroundings.⁶ These sensations point primarily to a problem in the labyrinths of the inner ear, peripheral lesions of CN VIII, or lesions in its central pathways or nuclei in the brain.

If there is true vertigo, distinguish peripheral from central neurologic causes (see Chapter 24, Nervous System, p. 855).

Establish the time course of symptoms, as well as any associated symptoms or triggers (such as loud noises, bright lights, standing from sitting). Check for nausea, vomiting, double vision, and gait disturbance. Review the patient’s medications. Proceed with a careful neurologic examination focusing on the presence of **nystagmus** and focal neurologic signs.

Vertigo represents vestibular disease, usually from peripheral causes in the inner ear such as benign positional vertigo, labyrinthitis, vestibular neuritis, and Ménière disease. Ataxia, diplopia, and dysarthria signal central neurologic causes in the cerebellum or brainstem such as cerebral vascular disease or posterior fossa tumor; also consider vestibular migraine.⁶ Feeling lightheaded, weak in the legs, or about to faint points to presyncope from arrhythmia, orthostatic hypotension, or vasovagal stimulation.

Rhinorrhea and Nasal Congestion

Rhinorrhea refers to drainage from the nose and is often associated with *nasal congestion*, a sense of stuffiness or obstruction. These symptoms are frequently accompanied by sneezing; watery eyes; throat discomfort; and itching in the eyes, nose, and throat.⁷

Causes include viral infections, allergic rhinitis (“hay fever”), and vasomotor rhinitis. Itching favors an allergic cause.

Do symptoms occur when colds are prevalent and last less than 7 days? Do they occur during the same season each year when pollens are in the air? Are symptoms triggered by specific animal or environmental exposures? Are there indoor environmental triggers such as dust or animals?

Seasonal onset or environmental triggers suggests allergic rhinitis.

What remedies has the patient used? For how long? And how well do they work?

Drug-induced rhinitis occurs with excessive use of topical decongestants or intranasal use of cocaine.

Is nasal or sinus congestion preceded by a viral upper respiratory tract infection (URI)? Is there purulent nasal discharge, loss of smell, tooth pain, facial pain made worse by bending forward, ear pressure, cough, or fever?

Acute bacterial sinusitis (*rhinosinusitis*), is unlikely until viral URI symptoms persist more than 7 days; both purulent drainage and facial pain should be present for diagnosis (sensitivity and specificity are above 50%).^{8–10}

Ask about drugs that may induce nasal stuffiness.

Inquire about all medications or drugs, particularly oral contraceptives, alcohol, and cocaine.

Is the nasal congestion only on one side?

Consider a deviated nasal septum, nasal polyp, foreign body, granulomatous disease, or carcinoma.

Epistaxis

Epistaxis is bleeding from the nasal passages. Bleeding can also originate in the paranasal sinuses or nasopharynx. Note that bleeding from posterior nasal

structures may pass into the throat instead of out through the nostrils. Ask the patient to pinpoint the source of the bleeding. Is it from the nose, or has the patient actually coughed up blood (*hemoptysis*) or vomited blood (*hematemesis*)? These conditions have very different causes.

Local causes of epistaxis include trauma (especially nose-picking), inflammation, drying and crusting of the nasal mucosa, tumors, and foreign bodies.

Is epistaxis a recurrent problem? Has there been easy bruising or bleeding elsewhere in the body?

Anticoagulants, NSAIDs, vascular malformations, and coagulopathies can contribute to epistaxis.

PHYSICAL EXAMINATION: GENERAL APPROACH

Both the ears and nose require external and internal examination. The examination for the ear begins externally with the inspection and palpation of the auricle and surrounding tissues. Attention is then directed to the internal structures, including the ear canal and eardrum, using an otoscope. The external nose is first examined in the nasal examination. Subsequently the anterior nasal cavity can also be inspected with an otoscope.

Key Components of the Ear Examination

- Inspect the auricle and surrounding tissue (deformities, lumps, pits, or skin lesions).
- Move the auricle and palpate the auricle, tragus and mastoid (tenderness).
- Examine ear canals and tympanic membranes with an otoscope.
 - Inspect the ear canal (cerumen, discharge, foreign bodies, redness of the skin, or swelling).

- Inspect the tympanic membrane and malleus (color, contour, perforations, mobility).
- Test auditory acuity or gross hearing with the whispered voice test.
- If hearing loss or difficulty is present, determine sensorineural versus conductive hearing loss with tuning fork tests.
 - Test lateralization if unilateral hearing loss or difficulty (Weber) is present.
 - Compare air conduction versus bone conduction (Rinne).

TECHNIQUES OF EXAMINATION

Auricle

Inspect the auricle and surrounding tissue for deformities, lumps, pits, or skin lesions.

See [Table 13-2, Lumps on or Near the Ear](#), p. 414.

If ear pain, discharge, or inflammation is present, move the auricle up and down, press the tragus (*tug test*), and press firmly just behind the ear over the mastoid.

Movement of the auricle and tragus is painful in acute otitis externa (inflammation of the ear canal), but *not* in otitis media (inflammation of the middle ear).

Tenderness behind the ear occurs in otitis media and mastoiditis.

Otitis media can occasionally progress to acute mastoiditis, which presents with postauricular swelling, fluctuance, erythema, and significant tenderness. **Bullous myringitis** is also a common sequela presenting with painful hemorrhagic vesicles on the tympanic membrane. Both of these conditions require urgent, often surgical, management by an otolaryngologist.

Ear Canal and Tympanic Membrane

As shown in [Box 13-1](#), to examine the ear canal and tympanic membrane, use an otoscope with the largest ear speculum that inserts easily into the canal.

Box 13-1. Examining the Ears with the Otoscope

- Position the patient's head so that you can see comfortably through the otoscope.
- Straighten the right ear canal using the fingers of your left hand to grasp the auricle firmly but gently and pull it upward, backward, and slightly away from the head.
- Hold the otoscope handle securely with the right hand between your thumb and fingers, and brace your remaining right fingers against the patient's face. Your right hand and instrument can then follow unexpected movements by the patient.
- Insert the speculum gently into the ear canal, directing it somewhat down and forward and through the hairs, if any.



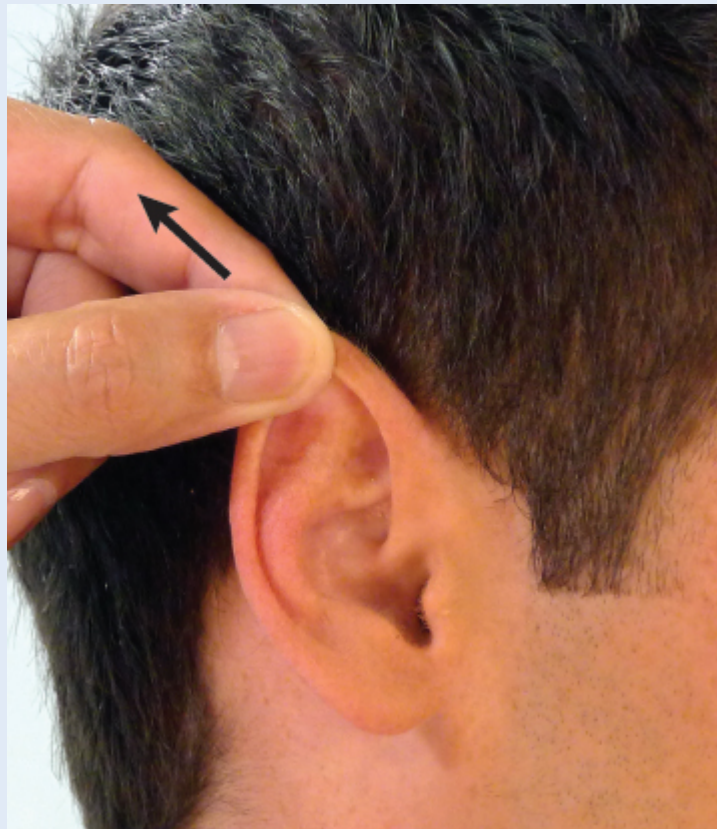

Straightening the ear canal to insert the otoscope speculum.

- Switch hands when examining the left ear by holding the otoscope with your left hand and straightening the ear canal with your right hand.
- If you are uncomfortable switching hands for the left ear, as shown in the figure below, you may reach over that ear to pull it up and back with your left hand and hold the

otoscope steady with your right hand as you gently insert the speculum.



Bracing the otoscope with the right hand against the face and examining the right ear



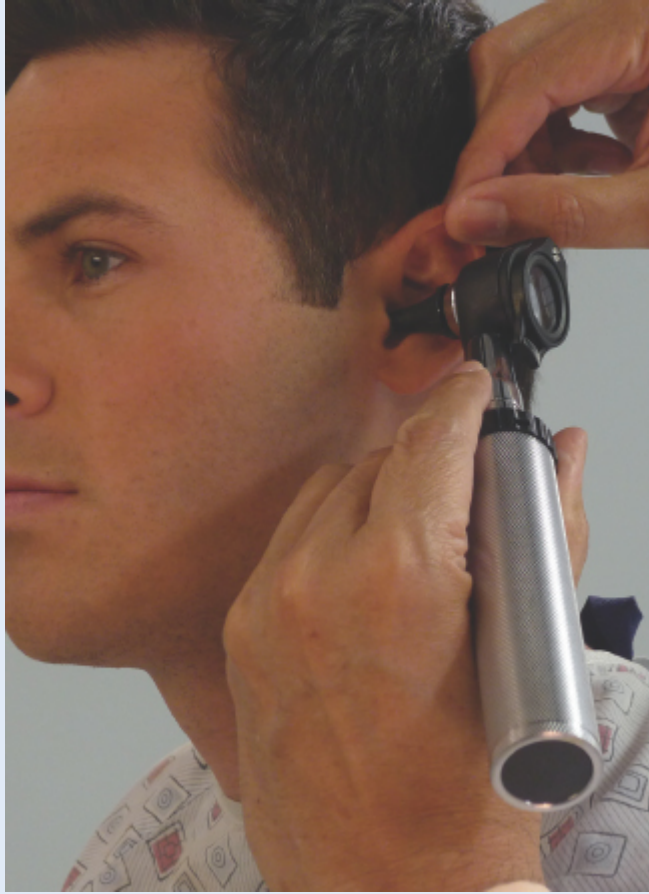

Bracing the otoscope with the left hand against the face and examining the left ear.

Nontender nodular swellings covered by normal skin deep in the ear canals suggest osteomas or exostoses (Fig. 13-10). These are nonmalignant overgrowths, which may obscure the tympanic membrane.



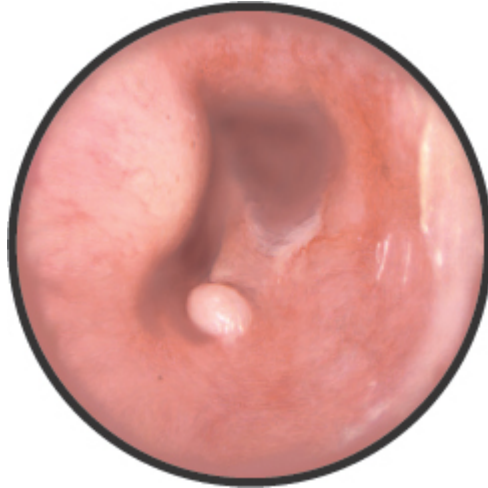

FIGURE 13-10. Exostosis.

Inspect the ear canal, noting any discharge, foreign bodies, redness of the skin, or swelling. Cerumen, which varies in color and consistency from yellow and flaky to brown and sticky or even to dark and hard, may wholly or partly obscure your view.

In acute otitis externa (Fig. 13-11), the canal is often swollen, narrowed, moist, erythematous or pale, and tender.

In chronic otitis externa, the skin of the canal is often thickened, red, and itchy.



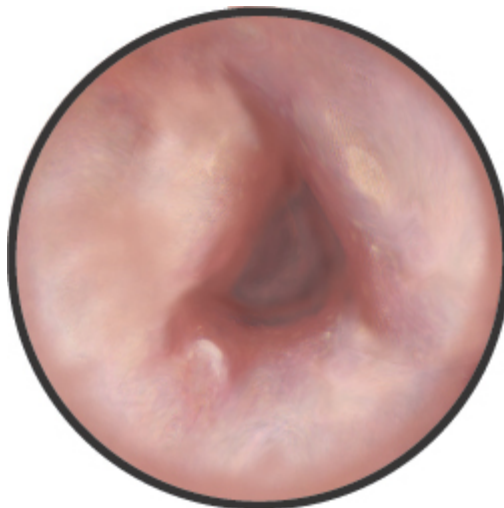

FIGURE 13-11. Acute otitis externa.

Inspect the tympanic membrane, noting its color and contour (Fig. 13-12). The cone of light—usually easy to see—helps to orient you.

Look for the red bulging tympanic membrane of acute purulent otitis media⁴ and for the amber color of a **serous effusion**.

See Table 13-3, Abnormalities of the Tympanic Membrane, pp. 415–416 and Chapter 21, Assessing Children: Infancy through Adolescence, Table 25-7, Abnormalities of the Eyes, Ears, and Mouth, p. 1069.

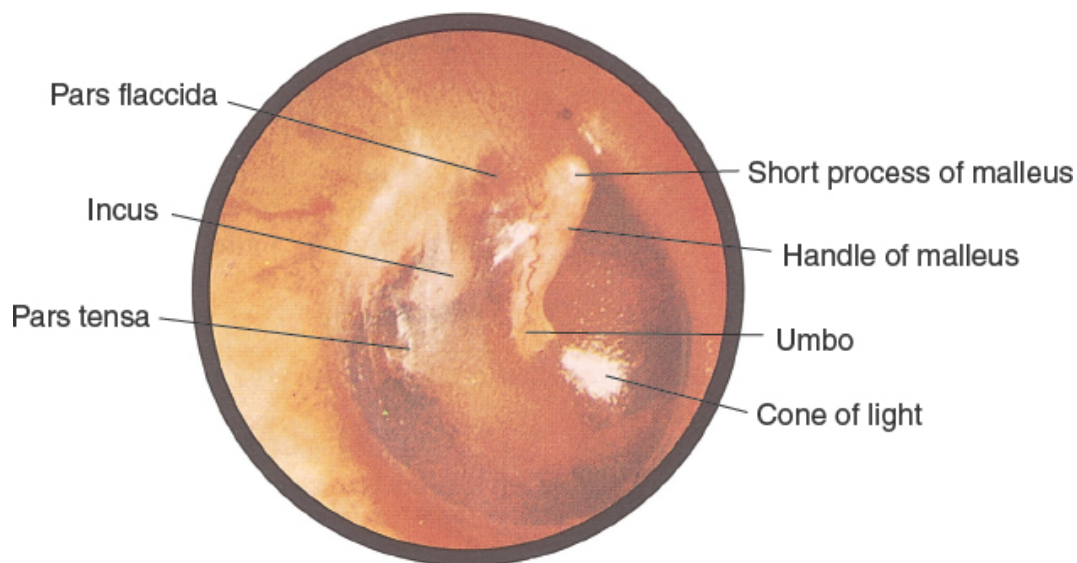

FIGURE 13-12. Anatomy of the right tympanic membrane.

Identify the handle of the malleus, noting its position, and inspect the short process of the malleus.

An unusually prominent short process and a prominent handle that looks more horizontal suggest a retracted tympanic membrane.

Gently move the speculum so that you can see as much of the tympanic membrane as possible, including the pars flaccida superiorly and the margins of the pars tensa. *Look for any perforations.* The anterior and inferior margins of the drum may be obscured by the curving wall of the ear canal. Mobility of the eardrum can be evaluated with a pneumatic otoscope (see Chapter 24, Assessing the Comatose Patient, p. 895).

A serous effusion, a thickened tympanic membrane, or purulent otitis media may decrease mobility. If there is a perforation, there will be no mobility.

Testing Auditory Acuity or Gross Hearing

To begin screening, ask the patient “Do you feel you have hearing loss or difficulty hearing?” Ask if the hearing loss or difficulty is more pronounced in one ear compared to the other.

Patients who answer “yes” are twice as likely to have a hearing deficit; for patients who report normal hearing, the likelihood of moderate to severe hearing impairment is only 0.13.¹¹

If the patient reports hearing loss, proceed to the whispered voice test (Box 13-2). The whispered voice test is a reliable screening test for hearing loss if the examiner uses a standardized and consistent method of testing. Positive likelihood ratio (LR) is 2.3 and negative LR is 0.73.^{11–14} This test detects significant hearing loss of greater than 30 dB. A formal hearing test is still the reference standard.

Box 13-2. Whispered Voice Test for Auditory Acuity

- Inform the patient that you will be whispering a combination of numbers and letters and then asking him or her to repeat the sequence.
- Then stand at arm's length (2 ft) behind the seated patient so that the patient cannot read your lips.
- Each ear is tested individually. Occlude the non-test ear with a finger and gently rub the tragus in a circular motion to prevent transfer of sound to the non-test ear.
- Exhale a full breath before whispering to ensure a quiet voice.
- Whisper a combination of three words of numbers and letters, such as 4-K-2 or 5-B-6.
 - If the patient responds correctly, hearing is considered normal for that ear.
 - If the patient responds incorrectly or not at all, the test is repeated once more using a different three-numeral/letter combination. It is important to use a different combination each time to exclude the effect of learning.
 - If the patient repeats at least three out of a possible total of six letters or numerals correctly, he or she has passed the screening test.
 - If the patient repeats less than three words correctly, conduct further testing by audiometry.
- Using a different number/letter combination, the other ear is then tested in a similar manner.

Note that older adults with *presbycusis* (sensorineural hearing loss related to age-appropriate changes in the auditory system) have higher frequency hearing loss, making them more likely to miss *sibilant* consonants (producing the sound of or a sound resembling that of the s or the sh), which have higher frequency sounds than vowels. The hearing loss is typically gradual, progressive, and bilateral.

Testing for Conductive versus Sensorineural Hearing Loss: Tuning Fork Tests

For patients failing the whispered voice test, the Weber and Rinne fork tests may help determine if the hearing loss is conductive or sensorineural in origin. However, their precision, or test–retest reproducibility, and their accuracy compared to air–bone gap reference standards have been questioned.¹³

Note also that tuning fork tests do not distinguish normal hearing from bilateral sensorineural loss or from mixed conductive–sensorineural loss. Sensitivity of the Weber test is about 55%; specificity for sensorineural loss is about 79%, and for conductive loss, 92%. Sensitivity and specificity of the Rinne test are 60% to 90% and 95% to 98%.¹⁵

To conduct these tests, make sure the room is quiet, and use a tuning fork of 512 Hz. These frequencies fall within the range of conversational speech, namely 500 to 3,000 Hz and between 45 and 60 dB.

- *Test for lateralization (Weber test).* Set the fork into light vibration by briskly stroking the prongs (the “U”) between the thumb and index finger or by tapping the prongs on your forearm just in front of your elbow. Place the base of the lightly vibrating tuning fork firmly on top of the patient’s head or on the midforehead (Fig. 13-13). Ask where the patient hears the sound best: “On one side or both sides?” Normally, the vibration is heard in the midline or equally in both ears. If nothing is heard, try again, pressing the fork more firmly on the head. Restrict this test to patients with unilateral hearing loss because patients with normal hearing may

lateralize, and patients with bilateral conductive or sensorineural deficits will not lateralize.

In unilateral conductive hearing loss, sound is heard in (lateralized to) the impaired ear. Explanations include otosclerosis, otitis media, perforation of the eardrum, and cerumen. See [Table 13-4, Patterns of Hearing Loss](#), p. 417.

In unilateral sensorineural hearing loss, sound is heard in the good ear.



FIGURE 13-13. Lateralization (Weber) test.

- *Compare air conduction (AC) and bone conduction (BC) (Rinne test).*
Place the base of a lightly vibrating tuning fork on the mastoid bone,

behind the ear and level with the canal (Fig. 13-14). When the patient can no longer hear the sound, quickly place the prongs of the fork close to the ear canal and ask if the patient hears a vibration (Fig. 13-15). Here, the prongs of the fork should face forward, which maximizes sound transmission for the patient. Normally, the sound is heard longer through air than through bone ($AC > BC$).

In conductive hearing loss, sound is heard through bone as long as or longer than it is through air ($BC = AC$ or $BC > AC$). In sensorineural hearing loss, sound is heard longer through air ($AC > BC$).



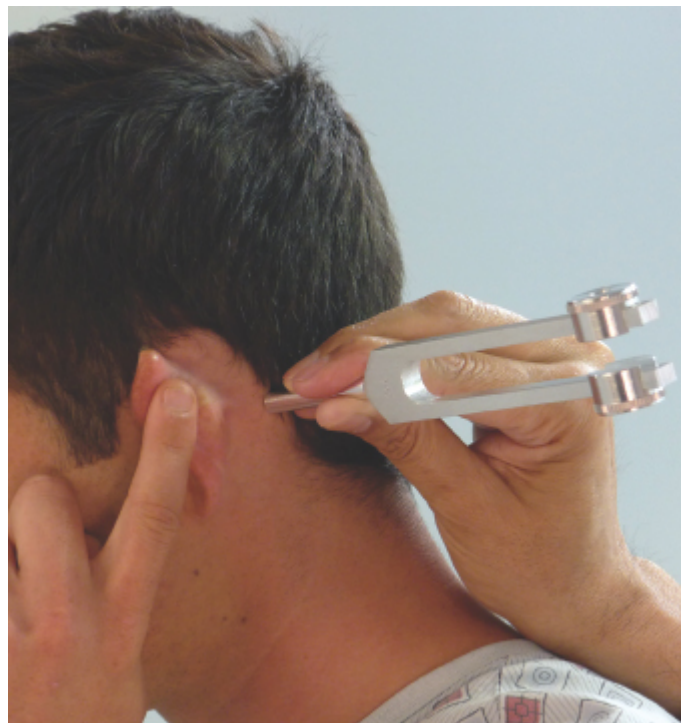

FIGURE 13-14. Rinne: Testing bone conduction.



FIGURE 13-15. Rinne: Testing air conduction.

Key Components of the Nose and Paranasal Sinus Examination

- Inspect the anterior and inferior surfaces of the nose (asymmetry, deformities, tenderness).
- Test for nasal obstruction on each ala nasi (if indicated).
- Inspect the nasal mucosa, nasal septum, inferior and middle turbinates, and corresponding meatuses with a light source or otoscope with large speculum (deviation, marked asymmetry, polyps, ulcers).
- Palpate the frontal sinuses (tenderness, pressure, fullness).
- Palpate the maxillary sinuses (tenderness, pressure, fullness).

Surface of the Nose

Inspect the anterior and inferior surfaces of the nose. Gentle pressure on the tip of the nose with your thumb usually widens the nostrils. Use a penlight or otoscope light to obtain a partial view of each nasal vestibule. If the nasal tip is tender, be gentle and manipulate the nose as little as possible. Note any asymmetry or deformity of the nose.

Tenderness of the nasal tip or ala suggests local infection such as a furuncle, particularly if there is a small erythematous and swollen area.

Test for nasal obstruction, if indicated, by pressing on each ala nasi in turn and asking the patient to breathe in.

Nasal Cavity and Mucosa

Inspect the inside of the nares with an otoscope and the largest available ear speculum. Tilt the patient's head back a bit and insert the speculum gently into the vestibule of each nostril, avoiding contact with the sensitive nasal septum (Fig. 13-16). Hold the otoscope handle to one side to avoid the patient's chin and improve your mobility. By directing the speculum posteriorly, then upward in small steps, try to see the inferior and middle turbinates, the nasal septum, and the narrow nasal passage between them, as shown in Figure 13-17. Some asymmetry of the two sides is normal.

Deviation of the lower septum is common and may be easily visible, as in Figure 13-18. Deviation seldom obstructs airflow.



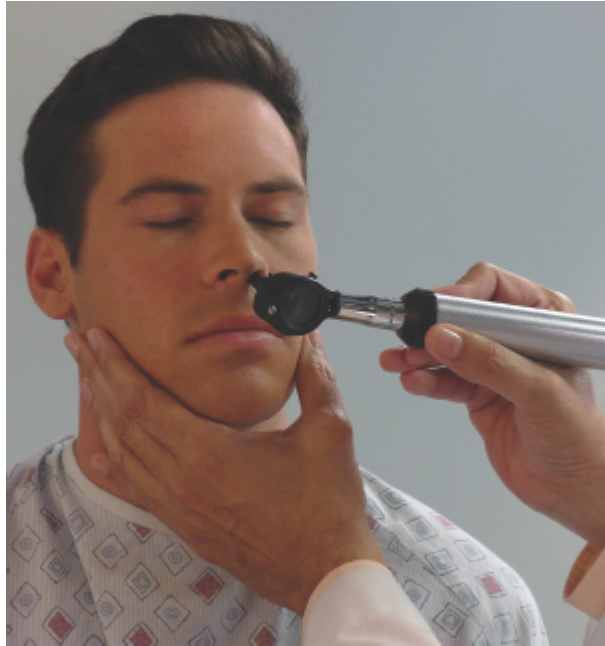

FIGURE 13-16. Inspecting inside the nares with an otoscope.

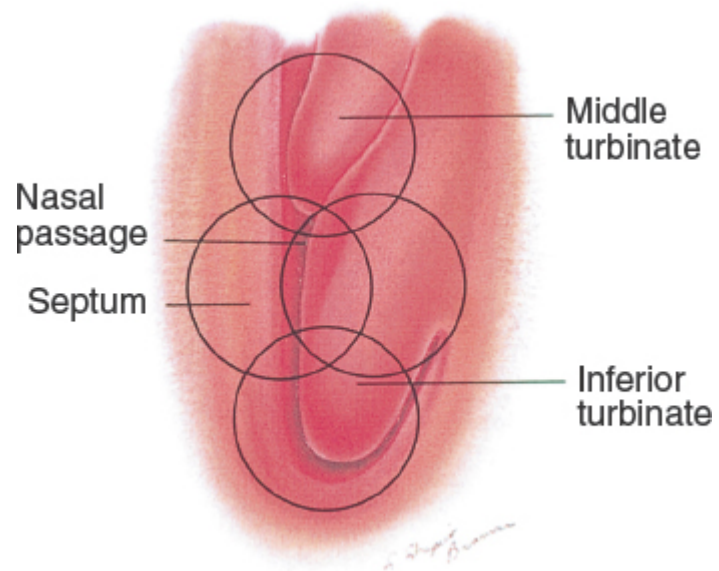

FIGURE 13-17. Inferior and middle turbinates.



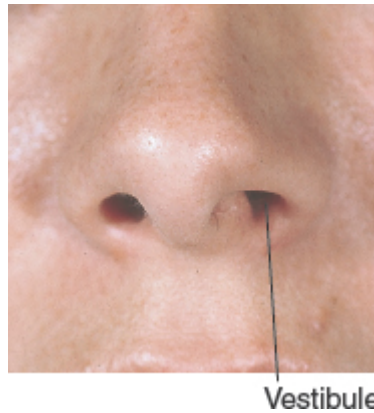

FIGURE 13-18. Deviation of the lower septum.

Inspect the nasal mucosa that covers the septum and turbinates. Note its color and any swelling, bleeding, or exudate. If exudate is present, note its character: clear, mucopurulent, or purulent. The nasal mucosa is normally somewhat redder than the oral mucosa.

In viral rhinitis, the mucosa is reddened and swollen; in allergic rhinitis, it may be pale, bluish, or red.

Nasal Septum

Inspect the nasal septum. Note any deviation, inflammation, or perforation of the septum. The lower anterior portion of the septum (where the patient's finger can reach) is a common source of *epistaxis* (nosebleed). Inspect for any abnormalities such as ulcers or polyps (Fig. 13-19).

Fresh blood or crusting may be seen. Causes of septal perforation include trauma, surgery, and intranasal use of cocaine or amphetamines, which also cause septal ulceration.

Nasal polyps are pale saclike growths of inflamed tissue that can obstruct the air passage or sinuses, seen in allergic rhinitis, aspirin sensitivity, asthma, chronic sinus infections, and cystic fibrosis.¹⁰

Malignant tumors of the nasal cavity occur rarely, associated with exposure to tobacco or chronically inhaled toxins.

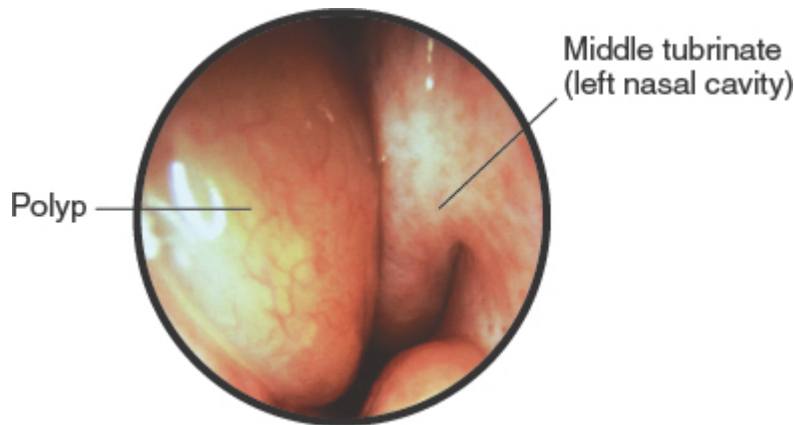

FIGURE 13-19. Nasal polyp.

Inspection of the nasal cavity through the anterior naris is usually limited to the vestibule, the anterior portion of the septum, and the lower and middle turbinates. Examination of posterior abnormalities requires a nasopharyngeal mirror, and its proper use is beyond the scope of this book. Remember to properly discard or clean and disinfect all nasal and ear specula after use.

Paranasal Sinuses

Palpate for sinus tenderness. Press up on the frontal sinuses from under the bony brows, avoiding pressure on the eyes (Fig. 13-20). Then press up on the maxillary sinuses (Fig. 13-21).

Local tenderness, together with symptoms such as facial pain, pressure or fullness, purulent nasal discharge, nasal obstruction, and smell disorder, especially when present for >7 days, suggest acute bacterial rhinosinusitis involving the frontal or maxillary sinuses.^{8–10,16}

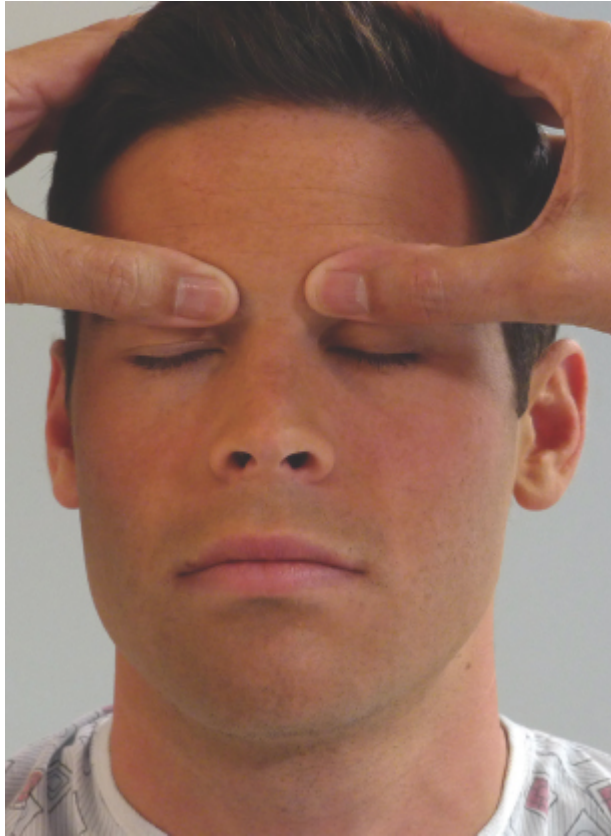

FIGURE 13-20. Palpating the frontal sinuses.



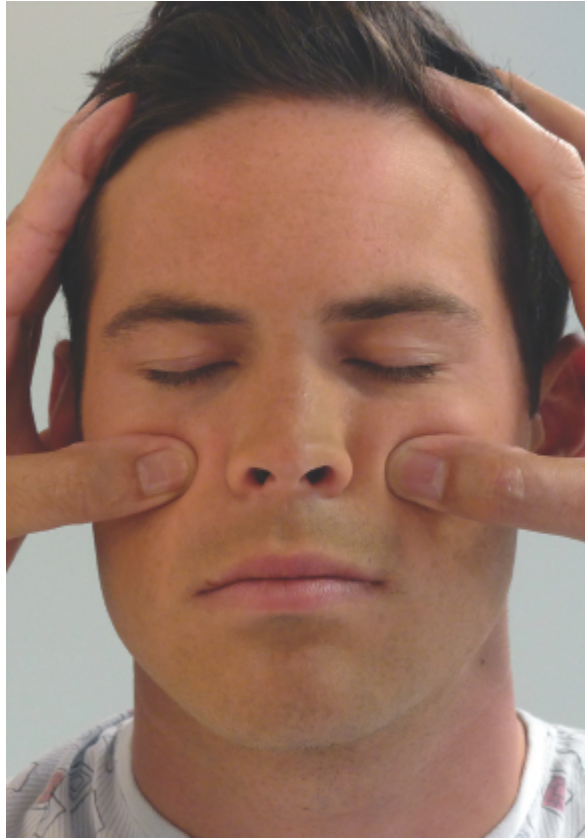

FIGURE 13-21. Palpating the maxillary sinuses.

RECORDING YOUR FINDINGS

Initially you may use sentences to describe your findings; later you will use phrases. The style in the next box contains phrases appropriate for most write-ups.

Recording the Head, Eyes, Ears, Nose, and Throat (HEENT) Examination

HEENT: Head—The skull is normocephalic/atraumatic (NC/AT). Hair with average texture. **Eyes**—Visual acuity 20/20 bilaterally. Sclera white, conjunctiva pink. Pupils are 4 mm constricting to 2 mm, equally round and reactive to light and accommodations (PERRLA). Disc margins sharp; no hemorrhages or exudates, no

arteriolar narrowing. **Ears**—Acuity good to whispered voice. External auditory canals (EACs) intact bilaterally. Tympanic membranes (TMs) intact and mobile, with good cone of light. 512 Tuning Fork (TF): Weber midline. Rinne AC > BC bilaterally. **Nose**—Nasal mucosa pink, septum midline; no sinus tenderness. **Throat (or Mouth)**—Oral mucosa pink, dentition good, pharynx without exudates.

Neck—Trachea midline. Neck supple; thyroid isthmus palpable, lobes not felt.

Lymph Nodes—No cervical, axillary, epitrochlear, inguinal adenopathy.

OR

Head—The skull NC/AT. Frontal balding. **Eyes**—Visual acuity 20/100 bilaterally. Sclera white; conjunctiva injected. Pupils constrict 3 mm to 2 mm, PERRLA. Disc margins sharp; no hemorrhages or exudates. Arteriolar-to-venous ratio (AV ratio) 2:4; no AV nicking. **Ears**—Acuity diminished to whispered voice; intact to spoken voice. Bilateral external auditory canals and TMs clear. **Nose**—Mucosa swollen with erythema and clear drainage. Septum midline. Tender over bilateral maxillary sinuses. Throat—Oral mucosa pink, dental caries in lower molars, pharynx erythematous, no exudates.

Neck—Trachea midline. Neck supple; thyroid isthmus midline, lobes palpable but not enlarged.

Lymph Nodes—Submandibular and anterior cervical lymph nodes tender, 1 cm × 1 cm, rubbery and mobile; no posterior cervical, epitrochlear, axillary, or inguinal lymphadenopathy.

These findings suggest bilateral hearing loss possibly due to sinus infection and accompanying nasopharyngeal and mucosal congestion.

HEALTH PROMOTION AND COUNSELING: EVIDENCE AND RECOMMENDATIONS

Important Topic for Health Promotion and Counseling

- Screening for hearing loss

SCREENING FOR HEARING LOSS

About 16% of U.S. adults over age 18 years report hearing loss, including a third of those older than 50 years and 80% of those 80 years and older.^{17,18} Hearing loss is frequently considered the inability to hear tones at frequencies between 500 and 4,000 Hz, the most important for speech processing. This impairment, which can adversely affect social, psychological, and cognitive functioning, often goes undetected and untreated. Unlike vision prerequisites for driving, there is no mandate for widespread hearing testing, and many adults avoid using hearing aids. Hearing loss can be accurately and reliably detected by a number of screening tests, including single-item screening test (e.g., “Do you have difficulty with your hearing?”), multi-item questionnaires (such as the Hearing Handicap Inventory for the Elderly—Screening Version, see p. 406), handheld audiometers, the watch tick test, the whispered voice test (see p. 407), and the finger rub test.¹⁷ The most common cause of hearing loss is *presbycusis*, age-related degeneration of hair cells in the ears, which leads to gradually progressive hearing loss, particularly for high-frequency sounds.¹⁹ Exposure to hazardous noise levels, including from occupational and other environmental sources, is the next leading risk factor for hearing loss, particularly in younger adults.²⁰ Other risk factors include history of inner ear infections, ototoxic drug exposures, and systemic illnesses such as diabetes mellitus. Hearing aids may improve hearing and quality of life for some adults with age-related hearing loss.

While screening trials can identify adults with hearing loss, the subsequent use of hearing aids is low, particularly among those without self-perceived hearing loss.^{21,22} The U.S. Preventive Services Task Force (USPSTF) pointed out that the effectiveness of any hearing screening strategy will depend on how likely persons who might benefit from hearing aids are to actually use them. Consequently, USPSTF concluded that evidence was insufficient to make a determination about screening adults 50 years of age and older for hearing loss (grade I recommendation).¹⁹ However, noise reduction and avoidance are recommended strategies for preventing or delaying hearing loss.²⁰

Table 13-1. Dizziness and Vertigo

“Dizziness” is a nonspecific term used by patients encompassing several disorders that clinicians must carefully sort out. A detailed history usually identifies the primary etiology. It is important to learn the specific meanings of the following terms or conditions:

- *Vertigo*—a spinning sensation accompanied by nystagmus and ataxia; usually from peripheral vestibular dysfunction (~40% of “dizzy” patients), but may be from a central brainstem lesion (~10%; causes include atherosclerosis, multiple sclerosis, vertebrobasilar migraine, or transient ischemic attack)
- *Presyncope*—a near faint from “feeling faint or lightheaded”; causes include orthostatic hypotension, especially from medication, arrhythmias, and vasovagal attacks (~5%)
- *Disequilibrium*—unsteadiness or imbalance when walking, especially in older patients; causes include fear of walking, visual loss, weakness from musculoskeletal problems, and peripheral neuropathy (up to 15%)
- *Psychiatric*—causes include anxiety, panic disorder, hyperventilation, depression, somatization disorder, alcohol, and substance abuse (~10%)
- *Multifactorial or unknown* (up to 20%)

	Onset	Duration and Course	Hearing	Tinnitus	Additional Features
Peripheral Vertigo					
<i>Benign Positional Vertigo</i>	Sudden, often when rolling onto the affected side or tilting up the head	Onset a few seconds to <1 min Lasts a few weeks, may recur	Not affected	Absent	Sometimes nausea, vomiting, nystagmus
<i>Vestibular Neuronitis</i>	Sudden	Onset hours to up to 2 wks May recur over 12–18 mo	Not affected	Absent	Nausea, vomiting, nystagmus
<i>Acute Labyrinthitis</i>	Sudden	Onset hours to up to 2 wks May recur over 12–18 mo	Sensorineural hearing loss—unilateral	May be present	Nausea, vomiting, nystagmus
<i>Ménière Disease</i>	Sudden	Onset several hours to ≥1 day Recurrent	Sensorineural hearing loss—fluctuating, recurs, eventually progresses	Present, fluctuating	Pressure or fullness in affected ear; nausea, vomiting, nystagmus
<i>Drug Toxicity</i>	Insidious or acute—linked to loop diuretics, aminoglycosides, salicylates, alcohol	May or may not be reversible Partial adaptation occurs	May be impaired	May be present	Nausea, vomiting
<i>Acoustic Neuroma</i>	Insidious from CN VIII compression, vestibular branch	Variable	Impaired, one side	Present	May involve CN V and VII
Central Vertigo					
	Often sudden (see causes above)	Variable but rarely continuous	Not affected	Absent	Usually with other brainstem deficits—dysarthria, ataxia, crossed motor and sensory deficits

Sources: Chan Y. *Curr Opin Otolaryngol Head Neck Surg.* 2009;17:200; Kroenke K et al. *Ann Intern Med.* 1992;117:898; Tusa RJ. *Neurol Clin.* 2001;19:23; Lockwood AH et al. *N Engl J Med.* 2002;347:904.

Sources: Chan Y. *Curr Opin Otolaryngol Head Neck Surg.* 2009;17:200; Kroenke K et al. *Ann Intern Med.* 1992;117:898; Tusa RJ. *Neurol Clin.* 2001;19:23; Lockwood AH et al. *N Engl J Med.* 2002;347:904.

Table 13-2. Lumps on or Near the Ear



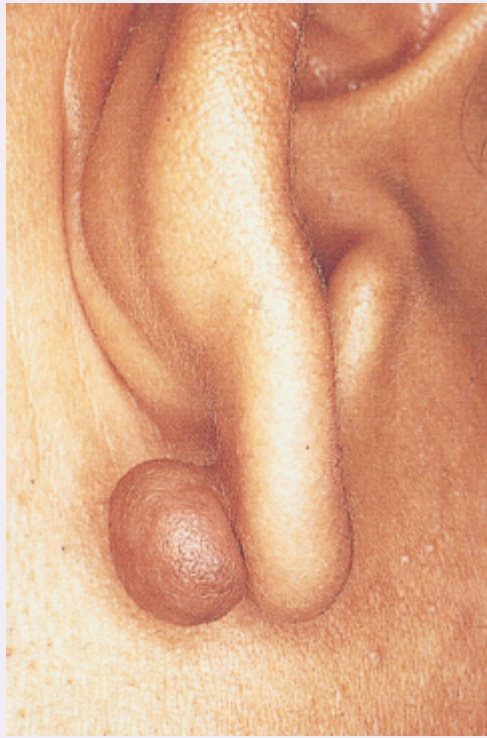

Keloid. A firm, nodular, hypertrophic mass of scar tissue extending beyond the area of injury.

It may develop in any scarred area but is most common on the shoulders and upper chest. A keloid on a pierced earlobe may have unwanted cosmetic effects.

Keloids are more common in people with darker skin and may recur following treatment.



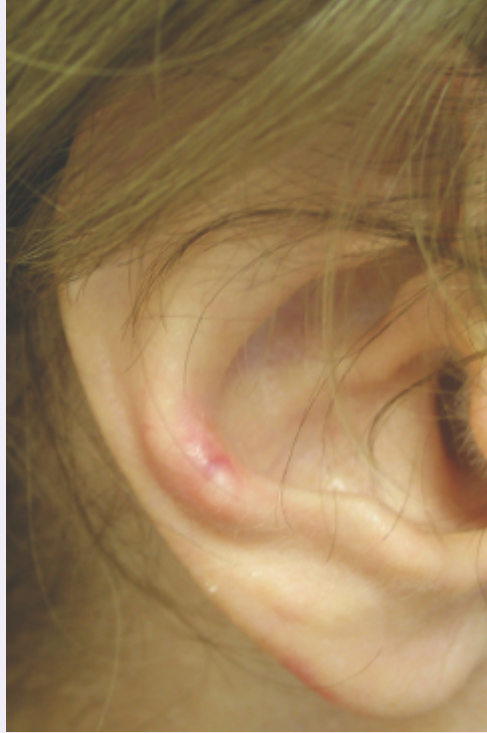

Tophi. A deposit of uric acid crystals characteristic of chronic tophaceous gout.

It appears as hard nodules in the helix or antihelix and may discharge chalky white crystals through the skin. It also may appear near the joints, hands (p. 825), feet, and other areas. It usually develops after chronic sustained high blood levels of uric acid.



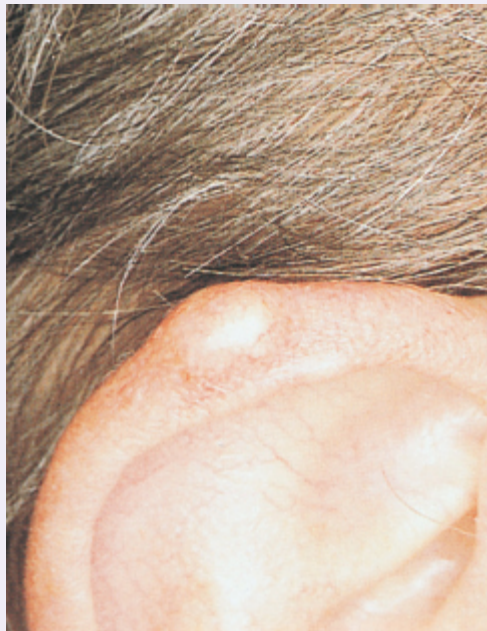

Cutaneous Cyst. Also known as a sebaceous cyst, a dome-shaped lump in the dermis forms a benign closed firm sac attached to the epidermis.

A dark dot (blackhead) may be visible on its surface. Histologically, it is usually either (1) an epidermoid cyst, common on the face and neck, or (2) a pilar (trichilemmal) cyst, common in the scalp. Both may become inflamed.



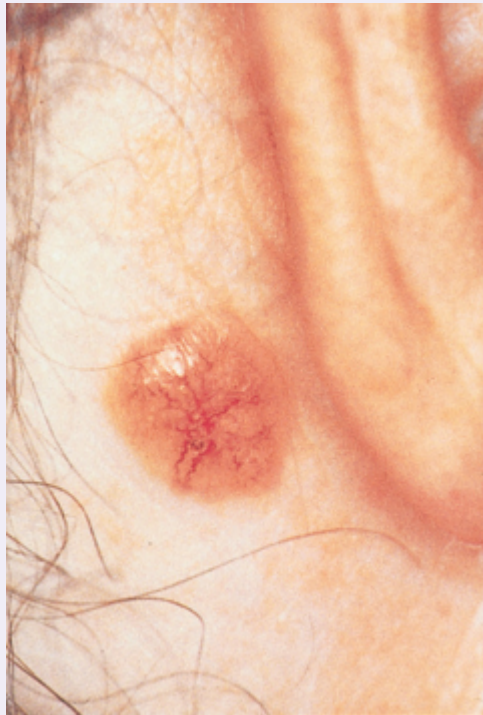

Chondrodermatitis helicis. This chronic inflammatory lesion starts as a painful, tender papule on the helix or antihelix. Reddening may occur. Biopsy is needed to rule out carcinoma.



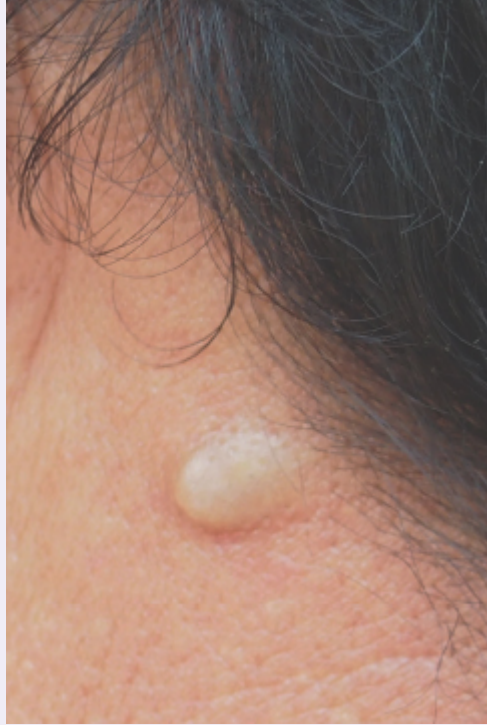

Basal Cell Carcinoma. This raised nodule shows the lustrous surface and telangiectatic vessels of basal cell carcinoma, a common slow-growing malignancy that rarely metastasizes. Growth and ulceration may occur.

These are more frequent in people with fair skin overexposed to sunlight.



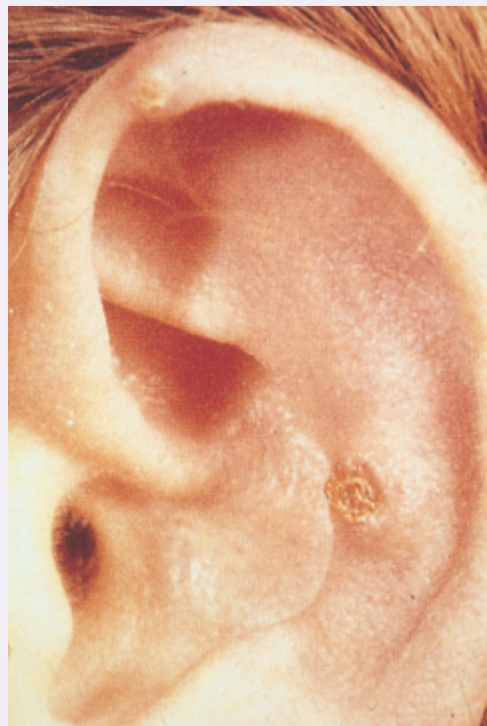

Rheumatoid Nodules. In chronic rheumatoid arthritis, look for small lumps on the helix or antihelix and additional nodules elsewhere on the hands and along the surface of the ulna distal to the elbow (p. 832), and on the knees and heels. Ulceration may result from repeated injuries. These nodules may antedate the arthritis.

Sources of photos: Keloid—Reprinted from Sams WM Jr, Lynch PJ, eds. Principles and Practice of Dermatology. Churchill Livingstone; 1990. Copyright © 1990 Elsevier. With permission; Chondrodermatitis Helicis—Image provided by Stedman's; Tophi—Weber J, Kelley J. Health Assessment in Nursing. 2nd ed. Wolters Kluwer; 2003, Fig. 12-2; Basal Cell Carcinoma—Phillips T, Dover J. N Engl J Med. 1992;326(3):169–178. Copyright © 1992 Massachusetts Medical Society. Reprinted with permission from Massachusetts Medical Society; Cutaneous Cyst—Shutterstock photo by jaojormami; Rheumatoid Nodules—Champion RH et al., eds. Rook/Wilkinson/Ebling Textbook of Dermatology. 5th ed. Blackwell Scientific; 1992. Copyright © 1992 by Blackwell Scientific Publications. Reprinted by permission of John Wiley & Sons, Inc.

Table 13-3. Abnormalities of the Tympanic Membrane



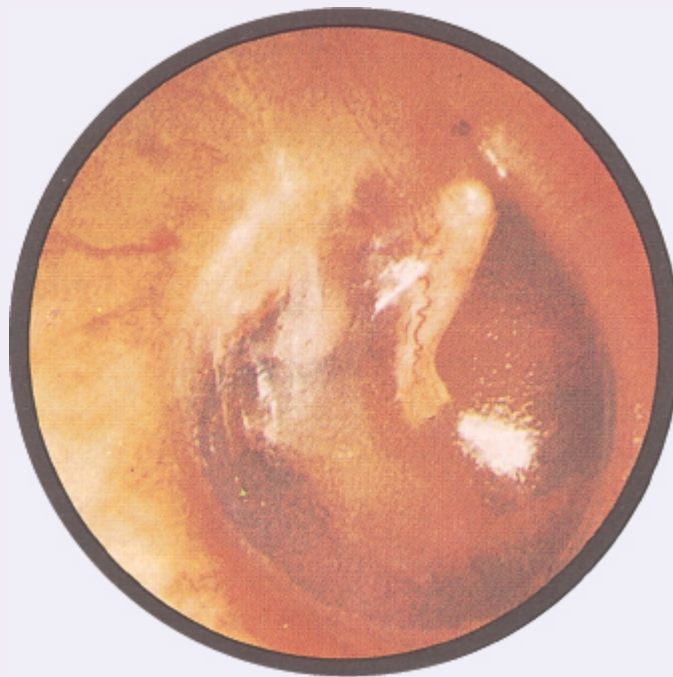

Normal Tympanic Membrane (Right)

This normal right tympanic membrane or eardrum, is pinkish gray. Note the malleus lying behind the upper part of the drum. Above the short process lies the pars flaccida. The remainder of the tympanic membrane is the pars tensa. From the umbo, the bright cone of light fans anteriorly and downward. Posterior to the malleus, part of the incus is visible behind the eardrum. The small blood vessels along the handle of the malleus are normal.



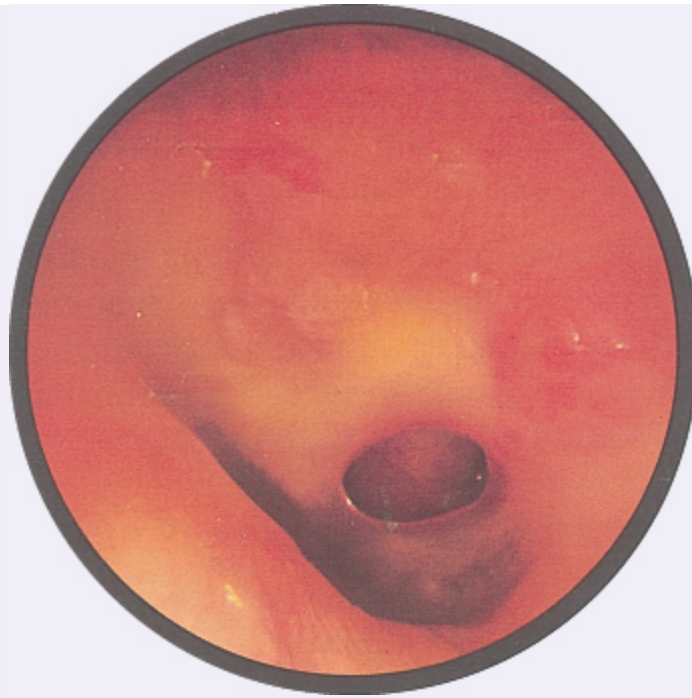

Perforation of the Tympanic Membrane

Perforations are holes in the eardrum, usually from purulent infections of the middle ear. They may be central, if not involving the edge of the drum, or marginal, when the edge is involved. When perforations heal the membrane covering the perforation may be notably thin and transparent; this is called a *monomer* and may be difficult to distinguish from a true perforation.

The more common central perforation is illustrated here. A reddened ring of granulation tissue surrounds the perforation, indicating chronic infection. The tympanic membrane itself is scarred, and no landmarks are visible. Discharge from the infected middle ear may drain out through the perforated opening, which often closes in the healing process, as in the next photo. There may be associated earache or even hearing loss, especially if the perforations are large.

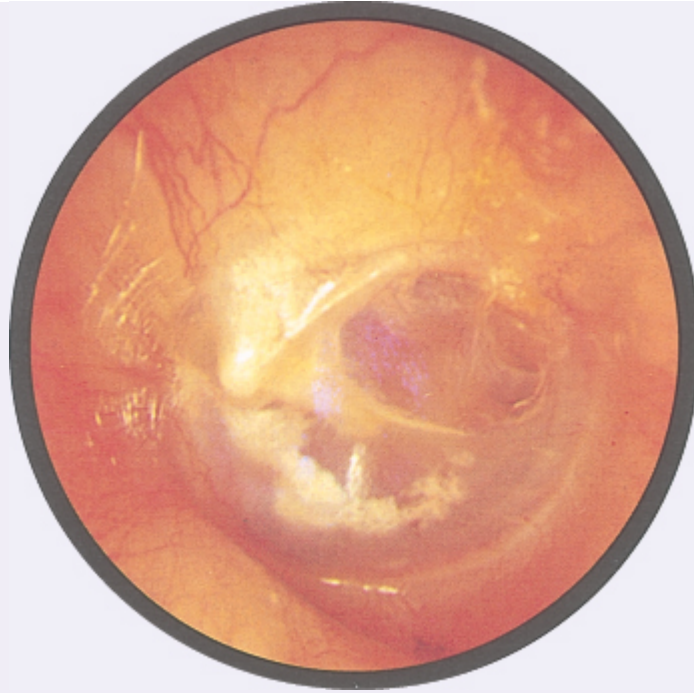

Tympanosclerosis

Tympanosclerosis is a scarring process of the middle ear from otitis media that involves deposition of hyaline and calcium and phosphate crystals in the tympanic membrane and middle ear. When severe it may entrap the ossicles and cause conductive hearing loss.

In the inferior portion of this left tympanic membrane, note the large, chalky white patch with irregular margins. It is typical of tympanosclerosis: a deposition of hyaline material within the layers of the tympanic membrane that sometimes follows a severe episode of otitis media. It does not usually impair hearing and is seldom clinically significant.

Other abnormalities in this tympanic membrane include a healed perforation (the large oval area in the upper posterior eardrum) and signs of a retracted tympanic membrane. A retracted tympanic membrane is pulled medially, away from the examiner's eye, and the malleolar folds are tightened into sharp outlines. The short process often protrudes sharply, and the handle of the malleus, pulled inward at the umbo, looks foreshortened and more horizontal.



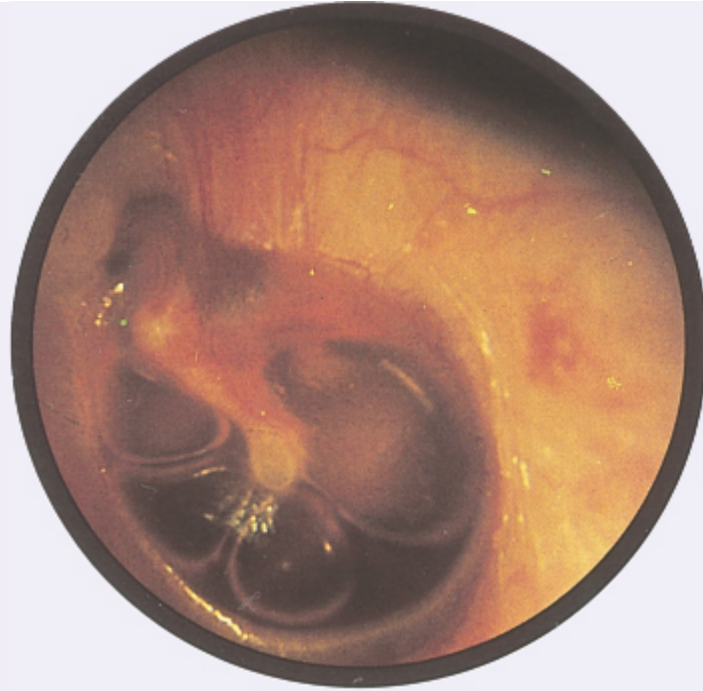

Serous Effusion

Serous effusions are usually caused by viral upper respiratory infections (otitis media with serous effusion) or by sudden changes in atmospheric pressure as from flying or diving (*otitic barotrauma*). The eustachian tube cannot equalize the air pressure in the middle ear and outside air. Air is absorbed from the middle ear into the bloodstream, and serous fluid accumulates in the middle ear instead. Symptoms include fullness and popping sensations in the ear, mild conduction hearing loss, and, sometimes, pain.

Amber fluid behind the eardrum is characteristic, as in this patient with otitic barotrauma. A fluid level, a line between air above and amber fluid below, can be seen on either side of the short process. Air bubbles (not always present) can be seen here within the amber fluid.

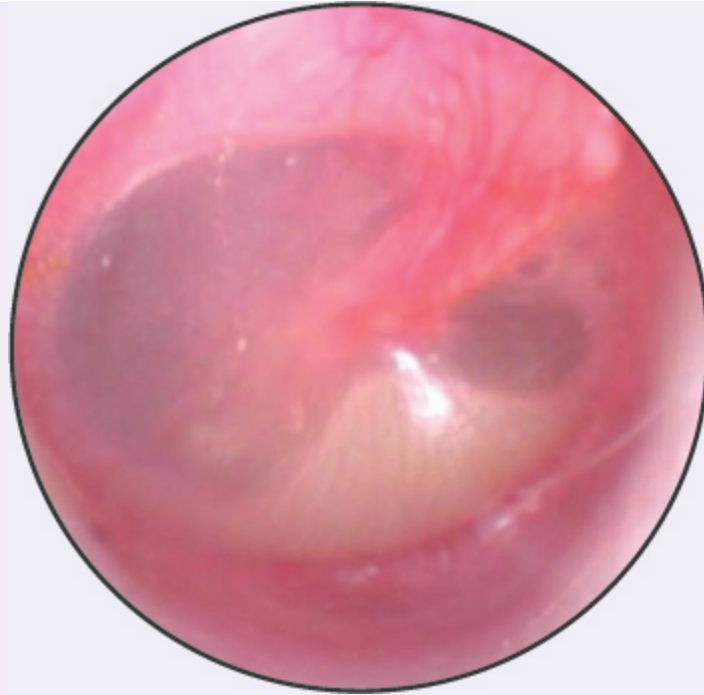

Acute Otitis Media with Purulent Effusion

Acute otitis media with purulent effusion is commonly caused by bacterial infection from *S. pneumoniae* or *H. influenzae*. Symptoms include earache, fever, and hearing loss. The tympanic membrane reddens, loses its landmarks, and bulges laterally, toward the examiner's eye.

Here the tympanic membrane is bulging with fluid level. A diffuse redness of the entire tympanic membrane often develops. Spontaneous rupture (perforation) of the tympanic membrane may follow, with discharge of purulent material into the ear canal.

Hearing loss is the conductive type. Acute purulent otitis media is much more common in children than in adults.



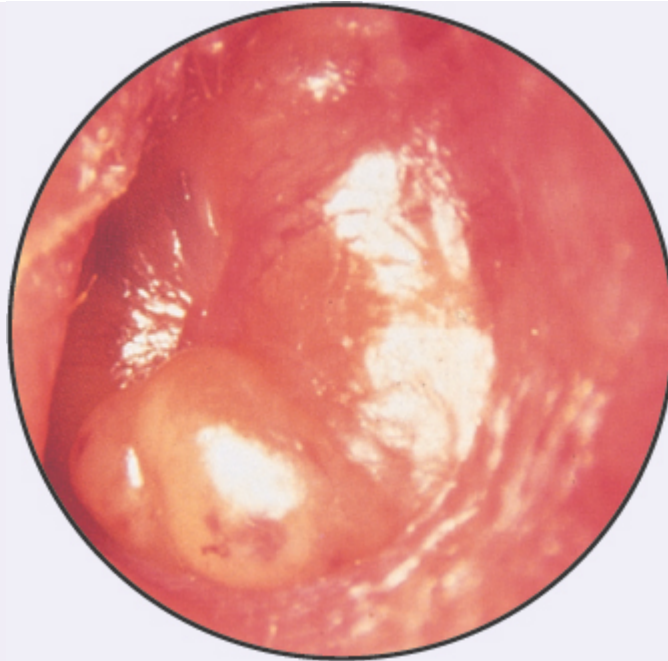

Bullous Myringitis

In bullous myringitis, painful hemorrhagic vesicles appear on the tympanic membrane, the ear canal, or both. Symptoms include earache, blood-tinged discharge from the ear, and conductive hearing loss.

In this image, a large vesicle (bulla) is discernible on the tympanic membrane. The eardrum is reddened, and its landmarks are obscured.

This condition is caused by *Mycoplasma*, viral, and bacterial otitis media.

Sources of photos: Normal Eardrum—Reprinted from Hawke M et al. Clinical Otoscopy: A Text and Colour Atlas. Churchill Livingstone; 1984. Copyright © 1984 Elsevier. With permission; Perforation of the Tympanic membrane, Tympanosclerosis—Courtesy of Michael Hawke, MD, Toronto, Canada; Serous Effusion—Reprinted from Hawke M et al. Clinical Otoscopy: A Text and Colour Atlas. Churchill Livingstone; 1984. Copyright © 1984 Elsevier. With permission; Acute Otitis Media—Johnson J. Bailey's Head and Neck Surgery. 5th ed. Wolters Kluwer; 2014, Figure 99-1; Bullous Myringitis—Jensen S. Nursing Health Assessment: A Best Practice Approach. 2nd ed. Wolters Kluwer Health/Lippincott Williams & Wilkins; 2011:406.

Table 13-4. Patterns of Hearing Loss

Conductive Loss	Sensorineural Loss
-----------------	--------------------



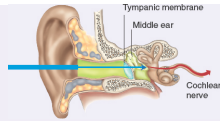

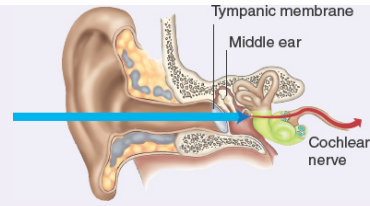

Pathophysiology	External or middle ear disorder impairs sound conduction to inner ear. Causes include foreign body, otitis media, perforated eardrum, and otosclerosis of ossicles.	Inner ear disorder involves cochlear nerve and neuronal impulse transmission to the brain. Causes include loud noise exposure, inner ear infections, trauma, acoustic neuroma, congenital and familial disorders, and aging.
Usual Age of Onset	Childhood and young adulthood, up to age 40 yrs	Middle or later years
Ear Canal and Tympanic Membrane	Abnormality usually visible, except in otosclerosis	Problem not visible
Effects	<p>Little effect on sound</p> <p>Hearing seems to improve in noisy environment</p> <p>Voice remains soft because inner ear and cochlear nerve are intact</p>	<p>Higher registers are lost, so sound may be distorted</p> <p>Hearing worsens in noisy environment</p> <p>Voice may be loud because hearing is difficult</p>
Weber Test (in Unilateral Hearing Loss)	Base of tuning fork at vertex Sound lateralizes to impaired ear—room noise not well heard, so detection of vibrations improves	Base of tuning fork at vertex Sound lateralizes to good ear—inner ear or cochlear nerve damage impairs transmission to affected ear
Rinne Test	<p>Base of tuning fork on mastoid bone; then prongs at external auditory meatus</p> <p>BC longer than or equal to AC ($BC \geq AC$)</p> <p>While air conduction through the external or middle ear is impaired, vibrations through bone bypass the problem to reach the cochlea.</p>	<p>Base of tuning fork on mastoid bone; then prongs at external auditory meatus</p> <p>AC longer than BC ($AC > BC$)</p> <p>The inner ear or cochlear nerve is less able to transmit impulses regardless of how the vibrations reach the cochlea. The normal pattern prevails.</p>

REFERENCES

1. Lasak JM, Allen P, McVay T, et al. Hearing loss: diagnosis and management. *Prim Care*. 2014;41(1):19–31.
2. Uy J, Forciea MA. In the clinic. Hearing loss. *Ann Intern Med*. 2013;158(7):ITC4-1.
3. Raviv D, Dror AA, Avraham KB. Hearing loss: a common disorder caused by many rare alleles. *Ann N Y Acad Sci*. 2010;1214:168–179.
4. Siddiq S, Grainger J. The diagnosis and management of acute otitis media: American Academy of Pediatrics Guidelines 2013. *Arch Dis Child Educ Pract Ed*. 2015;100(4):193–197.
5. Baguley D, McFerran D, Hall D. Tinnitus. *Lancet*. 2013;382(9904):1600–1607.
6. Hogue JD. Office evaluation of dizziness. *Prim Care*. 2015;42(2):249–258.
7. Wheatley LM, Togias A. Clinical Practice. Allergic rhinitis. *N Engl J Med*. 2015;372(5):456–463.
8. Foden N, Burgess C, Shepherd K, et al. A guide to the management of acute rhinosinusitis in primary care: management strategy based on best evidence and recent European guidelines. *Br J Gen Pract*. 2013;63(616):611–613.
9. Rosenfeld RM, Piccirillo JF, Chandrasekhar SS, et al. Clinical practice guideline (update): adult sinusitis executive summary. *Otolaryngol Head Neck Surg*. 2015;152(4):598–609.
10. Seidman MD, Gurgel RK, Lin SY, et al. Clinical practice guideline: allergic rhinitis executive summary. *Otolaryngol Head Neck Surg*. 2015;152(2):197–206.
11. Bagai A, Thavendiranathan P, Detsky AS. Does this patient have hearing impairment? *JAMA*. 2006;295(4):416–428.
12. McShefferty D, Whitmer WM, Swan IR, et al. The effect of experience on the sensitivity and specificity of the whispered voice test: a diagnostic accuracy study. *BMJ Open*. 2013;3(4):e002394.
13. Pirozzo S, Papinczak T, Glasziou P. Whispered voice test for screening for hearing impairment in adults and children: systematic review. *BMJ*. 2003;327(7421):967.
14. Eekhof JA, de Bock GH, de Laat JA, et al. The whispered voice: the best test for screening for hearing impairment in general practice? *Br J Gen Pract*. 1996;46(409):473–474.
15. McGee S. *Evidence Based Physical Diagnosis*. 4th ed. St. Louis, MO: Elsevier; 2018:200.
16. Kaplan A. Canadian guidelines for acute bacterial rhinosinusitis: clinical summary. *Can Fam Physician*. 2014;60(3):227–234.
17. Chou R, Dana T, Bougatsos C, et al. Screening adults aged 50 years or older for hearing loss: a review of the evidence for the U.S. preventive services task force. *Ann Intern Med*. 2011;154(5):347–355.
18. QuickStats: Percentage of Adults Aged ≥ 18 Years with Any Hearing Loss, by State—National Health Interview Survey, 2014–2016. *MMWR Morb Mortal Wkly Rep*. 2017;66(50):1389.
19. Moyer VA; U.S. Preventive Services Task Force. Screening for hearing loss in older adults: U.S. Preventive Services Task Force recommendation statement. *Ann Intern Med*. 2012;157(9):655–661.
20. Carroll YI, Eichwald J, Scinicariello F, et al. Vital signs: noise-induced hearing loss among adults—United States 2011–2012. *MMWR Morb Mortal Wkly Rep*. 2017;66(5):139–144.

21. Thodi C, Parazzini M, Kramer SE, et al. Adult hearing screening: follow-up and outcomes1. *Am J Audiol*. 2013;22(1):183–185.
22. Yueh B, Collins MP, Souza PE, et al. Long-term effectiveness of screening for hearing loss: the screening for auditory impairment—which hearing assessment test (SAI-WHAT) randomized trial. *J Am Geriatr Soc*. 2010;58(3):427–434.

CHAPTER 14

Throat and Oral Cavity

The Bates' suite offers these additional resources to enhance learning and facilitate understanding of this chapter:

- *Bates' Pocket Guide to Physical Examination and History Taking*, 9th edition
- *Bates' Visual Guide to Physical Examination* (Vol. 8: Nose, Mouth, and Neck)
- thePoint online resources, for students and instructors:
<http://thepoint.lww.com>

ANATOMY AND PHYSIOLOGY

Mouth, Gingiva, and Teeth

The *lips* are muscular folds that surround the entrance to the mouth. When opened, the gums (*gingiva*) and *teeth* are visible (Fig. 14-1). Note the scalloped shape of the *gingival margins* and the pointed *interdental papillae*.

The *gingiva* is firmly attached to the teeth and to the maxilla and mandible in which they are seated. In people with lighter skin, the gingiva is pale or coral pink and lightly stippled. In people with darker skin, it may be diffusely or partly brown (Fig. 14-2). A midline mucosal fold, called a *labial frenulum*, connects each lip with the gingiva. A shallow *gingival sulcus* between the gum's thin margin and each tooth is not readily visible (but is probed and measured by dentists and oral health professionals). Adjacent to the gingiva is the *alveolar mucosa*, which merges with the *labial mucosa* of the lip (Fig. 14-2).

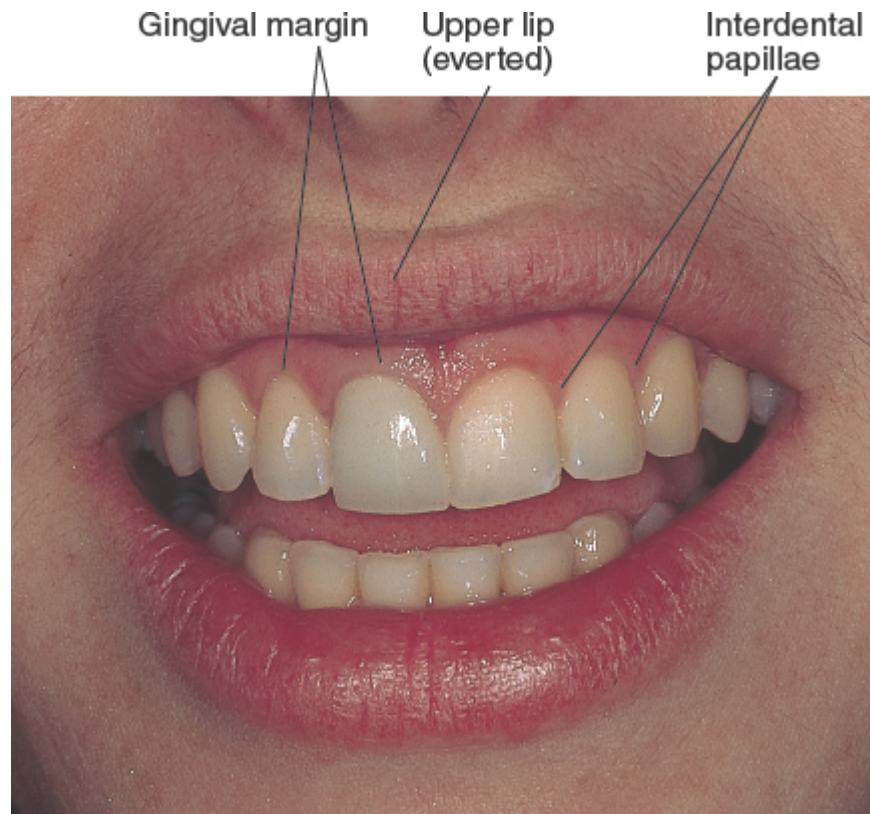

FIGURE 14-1. The mouth, gingiva, and teeth.

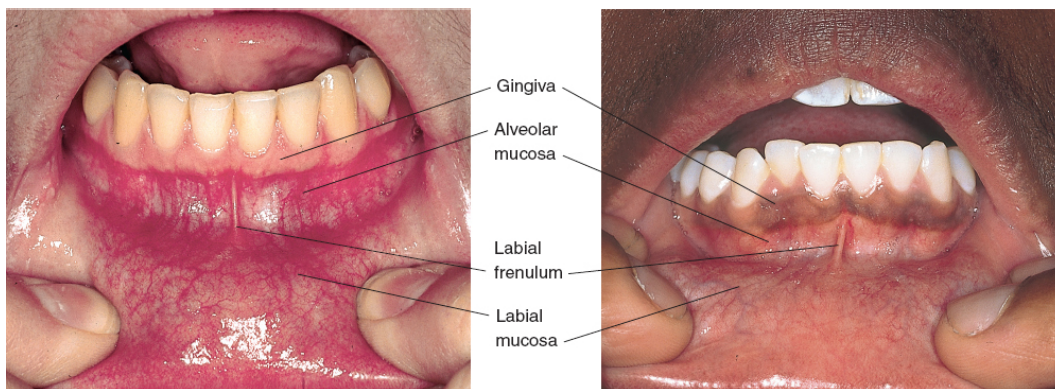

FIGURE 14-2. Alveolar and labial mucosa, labial frenulum.

Each tooth, composed chiefly of *dentin*, lies rooted in a bony socket with only its enamel-covered *crown* exposed. Small blood vessels and nerves enter the tooth through its apex and pass into the *pulp canal* and *pulp chamber* (Fig. 14-3).

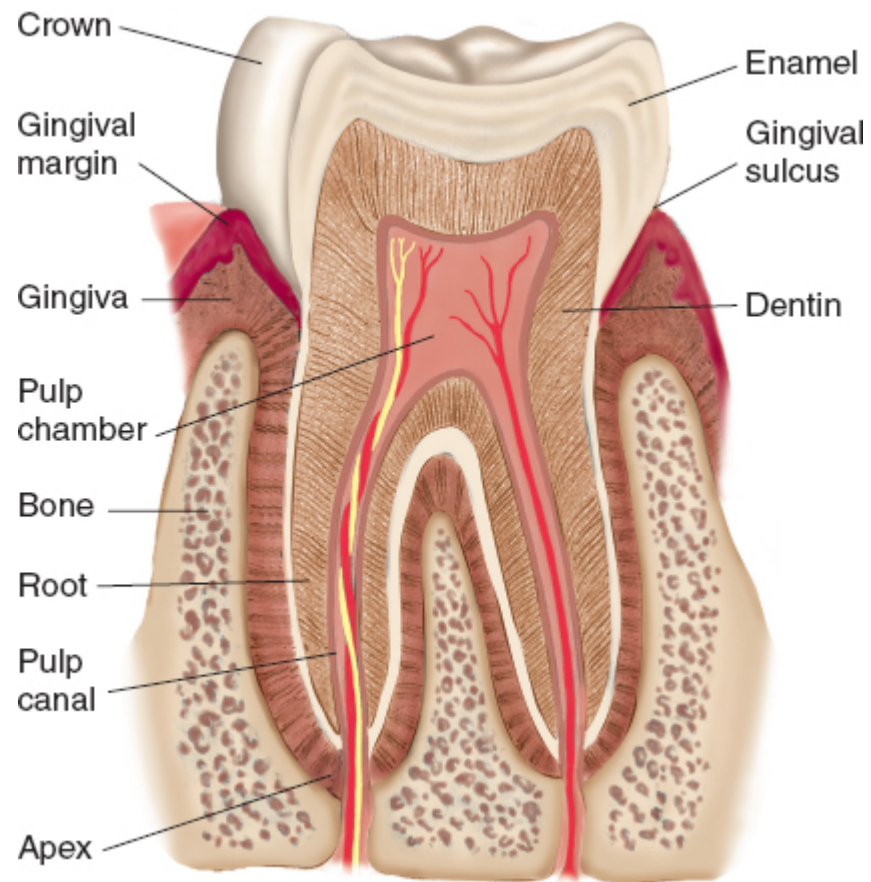

FIGURE 14-3. Anatomy of a tooth.

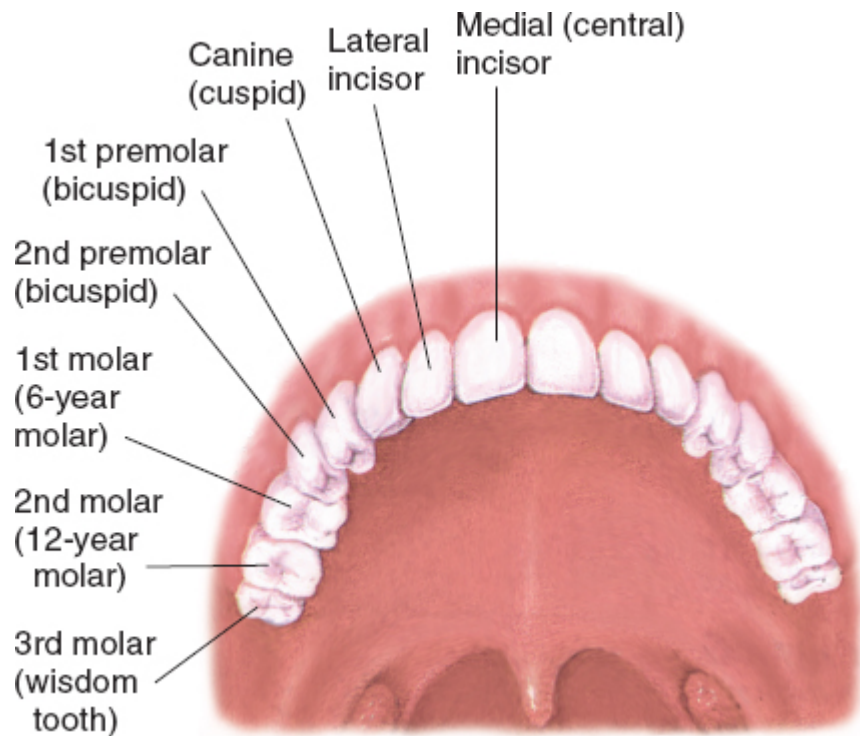

FIGURE 14-4. Adult teeth (upper jaw).

Note that there are 32 adult teeth, numbered 1 to 16 right to left on the upper jaw and 17 to 32 left to right on the lower jaw (Fig. 14-4).

Tongue

The dorsum of the tongue is covered with *papillae*, giving it a rough surface. Some of these papillae look like red dots, which contrast with the thin white coat that often covers the tongue (Fig. 14-5).

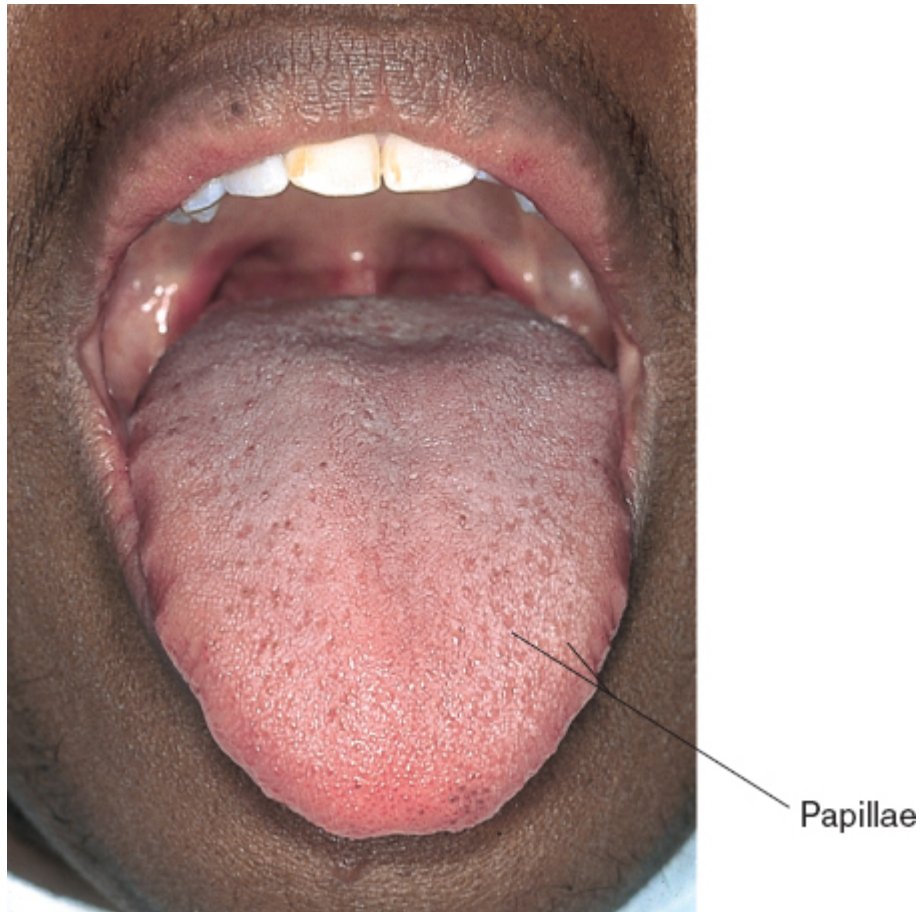

FIGURE 14-5. Dorsal papillae of the tongue.

The undersurface of the tongue has no papillae. Note the midline *lingual frenulum* that connects the tongue to the floor of the mouth and the ducts of the *submandibular gland* (*Wharton ducts*), which pass forward and medially (Fig. 14-6). They open on papillae that lie on each side of the lingual frenulum. The paired *sublingual salivary glands* lie just under the floor of the mouth mucosa.

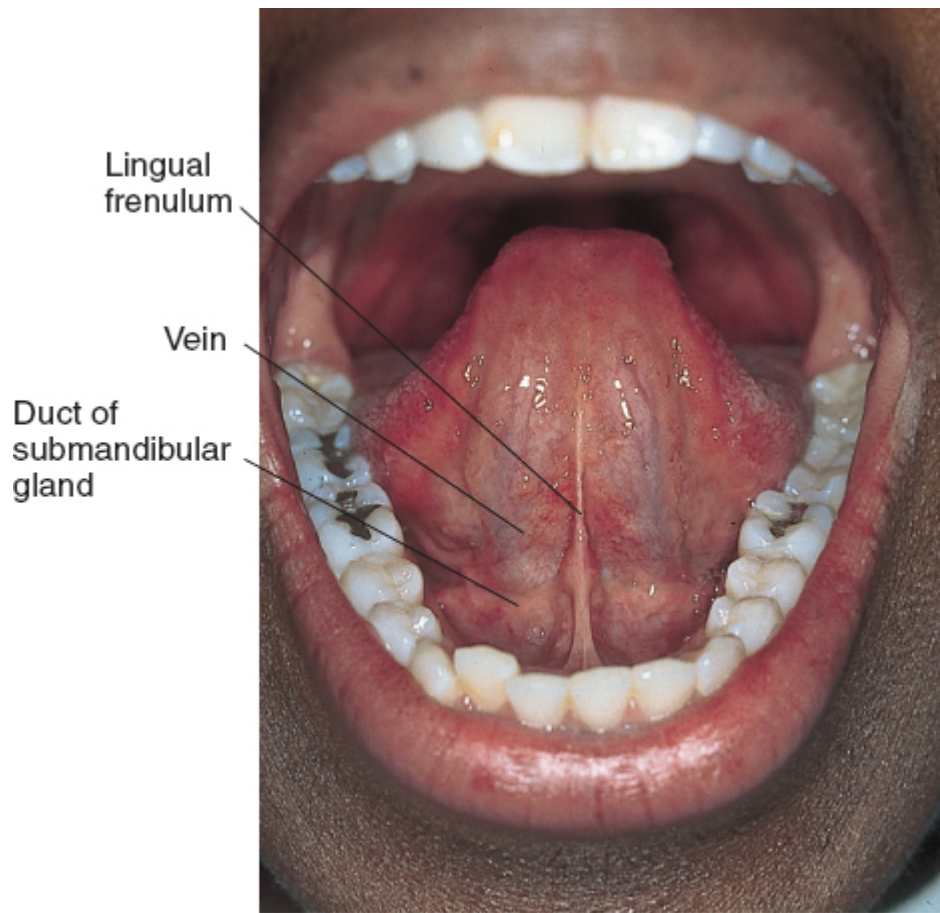

FIGURE 14-6. Undersurface of the tongue.

Pharynx

Above and behind the tongue rises an arch formed by the anterior and posterior pillars, the *soft palate*, and the *uvula* (Fig. 14-7). A meshwork of small blood vessels may web the soft palate. The *posterior pharynx* is visible in the recess behind the soft palate and tongue.

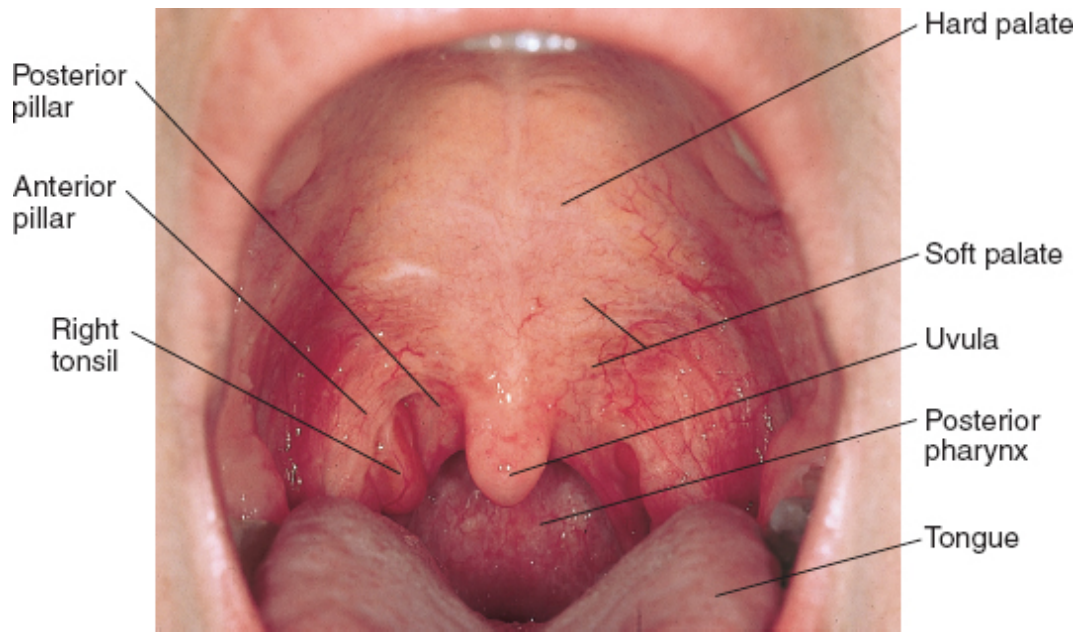

FIGURE 14-7. Anatomy of the posterior pharynx.

In [Figure 14-7](#), note the right *tonsil* protruding from the hollowed *tonsillar fossa*, or cavity, between the anterior and posterior pillars. In adults, tonsils are often small or absent, as in the empty left tonsillar fossa.

The *buccal mucosa* lines the cheeks. Each *parotid duct* (*Stensen duct*) opens onto the buccal mucosa near the upper second molar. Its location is frequently marked by its own small papilla ([Fig. 14-8](#)).

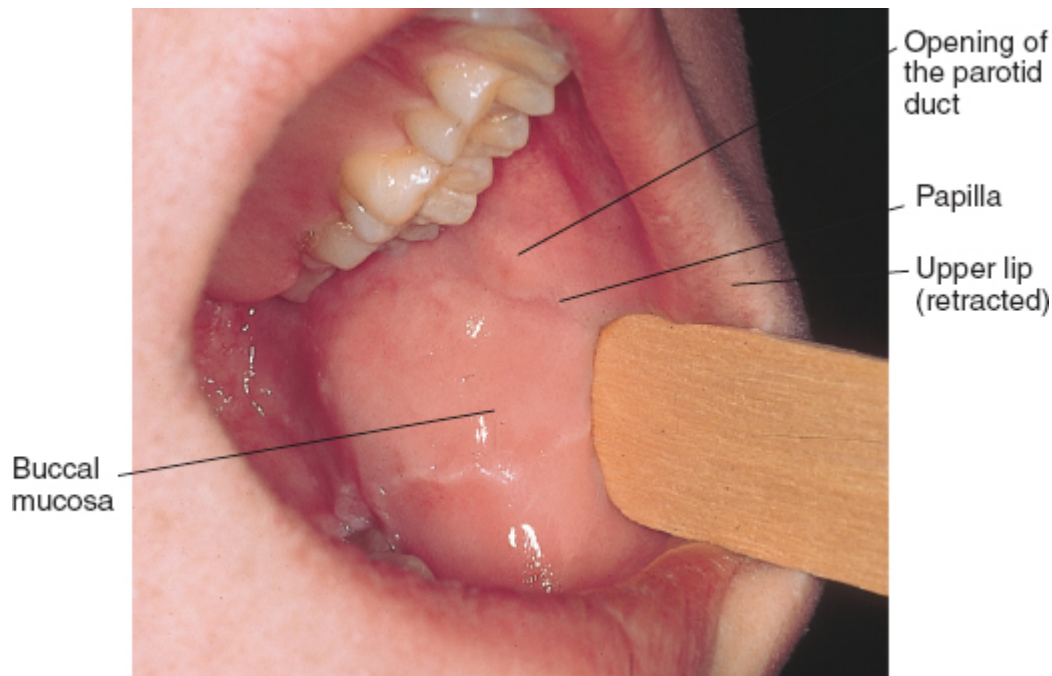

FIGURE 14-8. Buccal mucosa and opening of the parotid duct.

HEALTH HISTORY: GENERAL APPROACH

Many symptoms of the throat and oral cavity represent common benign processes, but sometimes these symptoms reflect a serious underlying condition. Careful attention to the interview and physical examination can often distinguish a common condition from a more worrisome underlying disease. Here we will review how to conduct a medical interview as it relates to conditions of the throat and oral cavity. These aspects will be useful in the context of performing the larger “HEENT” history, as head and neck symptoms are often interrelated.

Common or Concerning Symptoms

- Sore throat
- Gum swelling/bleeding gums
- Hoarseness
- Malodorous breath (*halitosis*)

Sore Throat

Sore throat or *pharyngitis* is a frequent complaint, usually associated with an acute upper respiratory illness (URI). However, sometimes a sore throat is the only symptom.

Abnormalities include **aphthous ulcers** and the sore smooth tongue of nutritional deficiency. See Table 14-4, Findings in or under the Tongue, pp. 438–439.

Centor's clinical prediction rules for streptococcal and *Fusobacterium necrophorum* pharyngitis have been used in the past to help guide diagnosis and treatment of bacterial infection: fever history, tonsillar exudates, swollen tender anterior cervical adenopathy, and absence of cough. However, the sensitivity and specificity of these rules are less than 90%, calling their validity into question due to a high rate of unnecessary antibiotic use. Current guidelines recommend rapid antigen testing or throat culture for diagnosis and treatment.^{1–4}

A *sore tongue* may result from local lesions such as **oral candidiasis**, as well as from systemic illness.

Bleeding or Swollen Gums

Bleeding from the gums, especially when brushing teeth, is a common symptom. Ask about local lesions and any tendency to bleed or bruise elsewhere.

Bleeding gums are usually caused by **gingivitis**. See Table 14-3, Findings in the Gums and Teeth (pp. 436–437).

Hoarseness

Hoarseness refers to a change in voice quality, often described as husky, rough, harsh, or lower pitched than usual.

Causes range from diseases of the larynx to extralaryngeal lesions that press on the laryngeal nerves.^{5,6}

Ask the patient about environmental allergies, acid reflux, smoking, alcohol use, and inhalation of fumes or other irritants. Also ask if the patient talks a great deal at work.

If hoarseness is acute, consider voice overuse, acute viral laryngitis, and possible neck trauma.

Is the problem chronic, lasting more than 2 weeks? Is there prolonged tobacco or alcohol use, cough or hemoptysis, weight loss, or unilateral throat pain?

If hoarseness lasts over 2 weeks, refer for laryngoscopy and consider causes such as reflux; vocal cord nodules; hypothyroidism; head and neck cancers including thyroid masses; and neurologic disorders like Parkinson disease, amyotrophic lateral sclerosis, or myasthenia gravis.^{5,6}

Malodorous Breath

Malodorous breath (*halitosis*) is an unpleasant or offensive odor emanating from the breath. Not all persons with malodorous breath are aware of it. Questions may include “Have you noticed any bad breath when you talk?” or “Has anyone mentioned to you that you have bad breath?” One thing to note is that even for a healthy mouth, there is often malodor upon waking from sleep, probably due to putrefaction of debris not cleared by low level salivation during sleep.

Common oral causes of breath malodor include poor oral hygiene, tobacco smoking, plaque retention on teeth and mouth appliances such as retainers and dentures, periodontal diseases (gingivitis, ulcers, periodontitis).^{7,8}

Causes of breath malodor may also be systemic. The most common ones are respiratory causes such as sinusitis, **tonsillitis**, pharyngitis, foreign bodies, neoplasms, abscesses, and bronchiectasis. Other systemic causes are uncommon such as gastric acid reflux, hepatic cirrhosis, poorly controlled diabetes mellitus, impaired fat digestion, and inborn errors of metabolism such as trimethylaminuria.^{9,10}

PHYSICAL EXAMINATION: GENERAL APPROACH

Examination of the mouth and pharynx requires appropriate lighting and thorough visual inspection and often palpation. The general integrity of the oral mucosa, lips, teeth and gingiva, palate, oral tongue, and pharynx, including the tonsils, should all be noted. Here we review key aspects of the examination which can then be interpreted in the greater context of the head and neck examination. If the patient wears dentures, offer a paper towel and ask the patient to remove them so that you can inspect the underlying mucosa.

Key Components of the Mouth and Pharynx Examination

- Inspect the lips (color, moisture, lumps, ulcers, cracking, or scaliness).
- Inspect the oral mucosa (discoloration, ulcers, white patches, nodules).
- Palpate the oral mucosa (if indicated for any lesions, thickening).
- Inspect the gingiva (erythema, discoloration, ulceration, swelling).
- Inspect the gum margins and interdental papillae (swelling, ulceration).
- Inspect the teeth (missing, discolored, misshapen, or abnormally positioned).
- Inspect the roof (hard palate) and floor of the mouth (erythema, discoloration, nodules, ulcerations, or deformities).
- Test the hypoglossal nerve, or CN XII (symmetry of tongue protrusion).
- Inspect the tongue (color, texture, lesions).
- Palpate the tongue (if indicated for any lesions, thickening).
- Inspect the soft palate, anterior and posterior pillars, uvula, tonsils, and pharynx (color, symmetry, exudate, swelling, ulceration, or tonsillar enlargement).
- Test the vagus nerve, or CN X (symmetry of uvula).

TECHNIQUES OF EXAMINATION

Lips and Oral Mucosa

Inspect the lips. Observe their color and moisture, and note any lumps, ulcers, cracking, or scaliness.

Watch for central cyanosis or pallor from anemia. See Table 14-1, Abnormalities of the Lips, pp. 430–431.

Inspect the oral mucosa. Look inside the patient's mouth with a good light source and the help of a tongue blade (Fig. 14-9). Inspect for discoloration, ulcers (Fig. 14-10), white patches, and nodules.

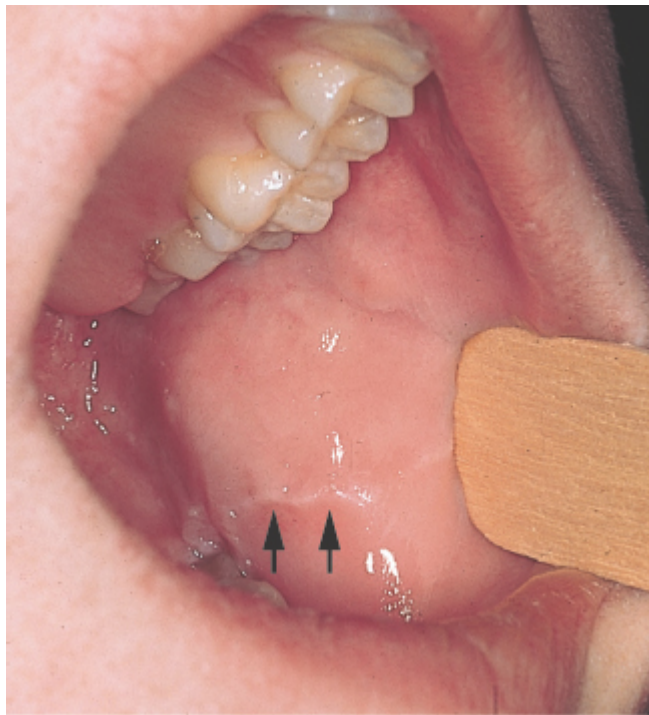

FIGURE 14-9. Inspecting the oral mucosa with a tongue blade.



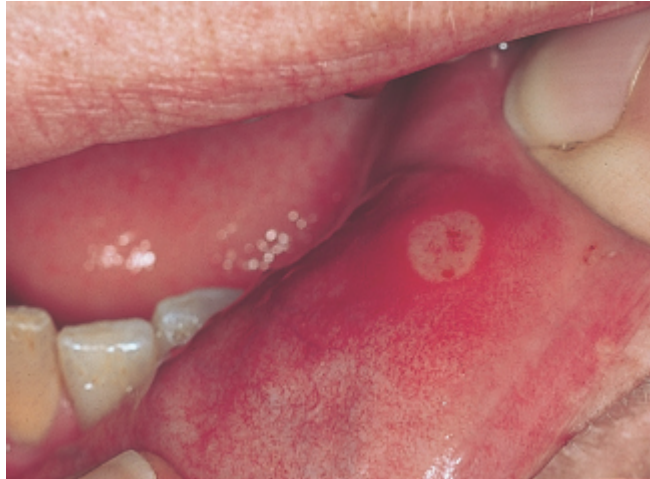

FIGURE 14-10. Aphthous ulcer on the labial mucosa of the lip.

If you detect any suspicious ulcers or nodules, put on a glove and palpate any lesions, noting any thickening or infiltration of the tissues that might suggest malignancy.

In the patient shown in [Figure 14-9](#), the wavy white line indicated by the arrows on the adjacent buccal mucosa developed where the upper and lower teeth meet, related to irritation from sucking or chewing.

See [Table 14-2](#), Findings in the Pharynx, Palate, and Oral Mucosa, pp. 432–435.

Bright red edematous mucosa underneath a denture suggests *denture stomatitis* (denture sore mouth). There may be ulcers or papillary granulation tissue.

Gums and Teeth

Inspect the gingiva. Note the color of the gums, which are normally pink. Brown patches may be present, especially but not exclusively in dark-skinned individuals.

Redness of the gingiva suggests gingivitis; a black line might indicate lead poisoning.

Inspect the gum margins and the interdental papillae for swelling or ulceration.

The interdental papillae are swollen in *gingivitis*. See Table 14-3, Findings in the Gums and Teeth, pp. 436–437.

Inspect the teeth. Are any of them missing, discolored, misshapen, or abnormally positioned? To assess tooth, jaw, or facial pain, carefully palpate the teeth for looseness and the gums with your gloved thumb and index finger.^{11,12}

Roof and Floor of the Mouth and the Tongue

Inspect the roof of the mouth (hard palate). Note for any erythema, discoloration, nodules, ulcerations, or deformities.

Torus palatinus is a startling but benign midline lump (Fig. 14-11).



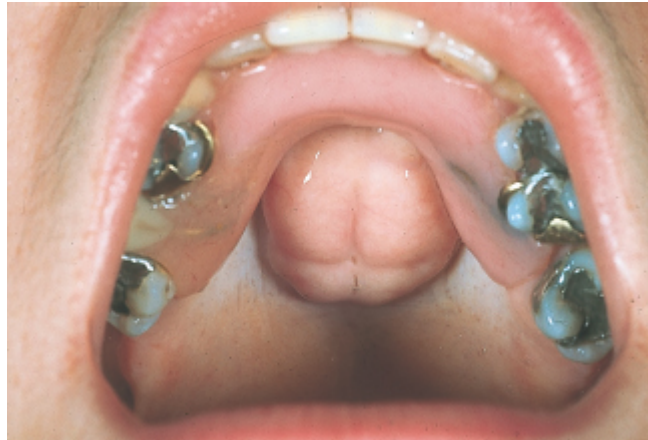

FIGURE 14-11. Torus palatinus.

Inspect the floor of the mouth. Note any white or reddened areas, nodules, or ulcerations.

Test the hypoglossal nerve (CN XII). Ask the patient to put out his or her tongue (Fig. 14-12). Inspect it for symmetry (Fig. 14-13).



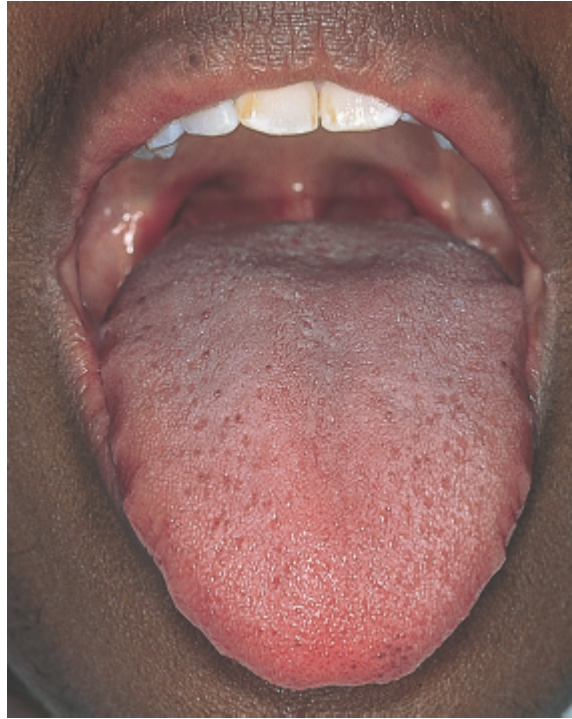

FIGURE 14-12. Inspecting the dorsum of the tongue.



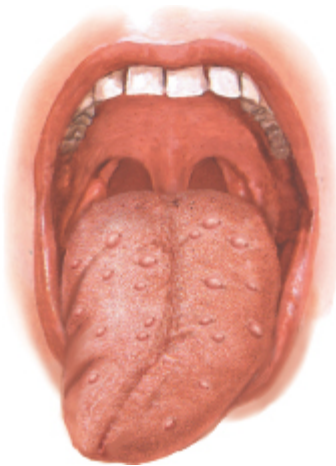

FIGURE 14-13. Asymmetric protrusion suggests a lesion of CN XII (tongue points toward the side of the lesion).

Inspect the tongue. Look especially at the sides and undersurface of the tongue, areas where cancer often develops. Note the color and texture of the dorsum of the tongue.

Men age >50 years, smokers, and heavy users of chewing tobacco and alcohol are at highest risk for cancers of the tongue

and oral cavity, usually squamous cell carcinomas on the side or base of the tongue. Any persistent nodule or ulcer, red or white, is suspect, especially if indurated. These discolored lesions represent **erythroplakia** and **leukoplakia**, respectively, and should be biopsied.^{13,14}

Palpate any lesions with gloved hands. Ask the patient to protrude the tongue. With your right hand, grasp the tip of the tongue with a gauze and gently pull it toward the patient's left. Inspect the side of the tongue, and then palpate it with your gloved left hand, feeling for any induration (Figs. 14-14 and 14-15). Reverse the procedure for the other side.

Note the carcinoma on the left side of the tongue in Figure 14-15. Inspection and palpation remain the standard for detection of oral cancers.¹⁵⁻¹⁷

See Table 14-4, Findings in or under the Tongue, pp. 438–439.



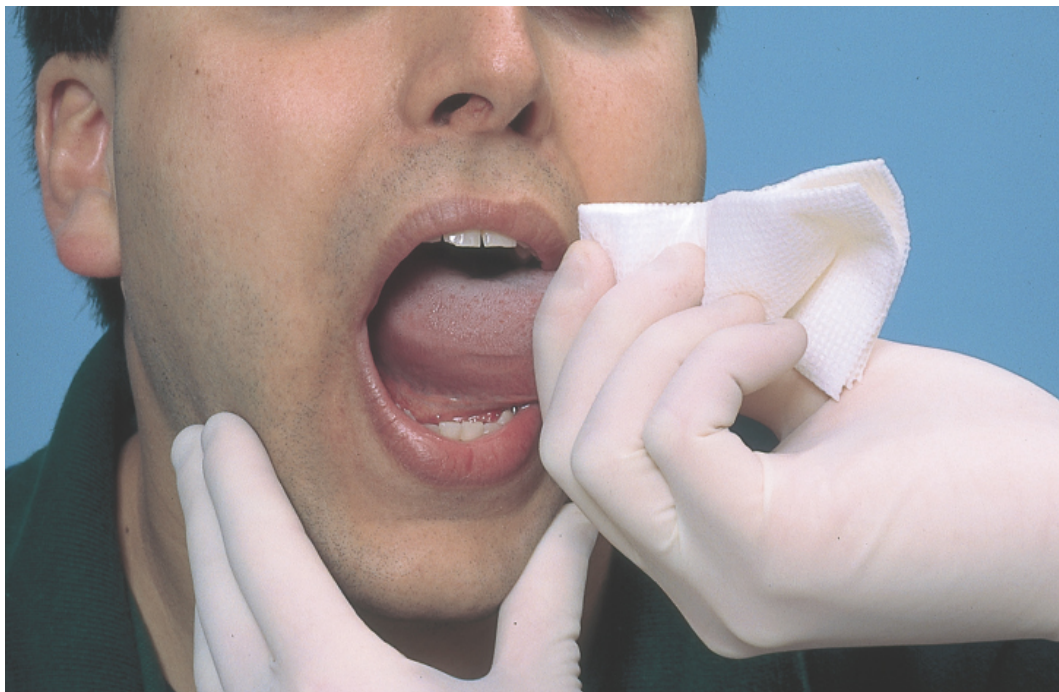

FIGURE 14-14. Grasping the tongue and inspecting its lateral margins.



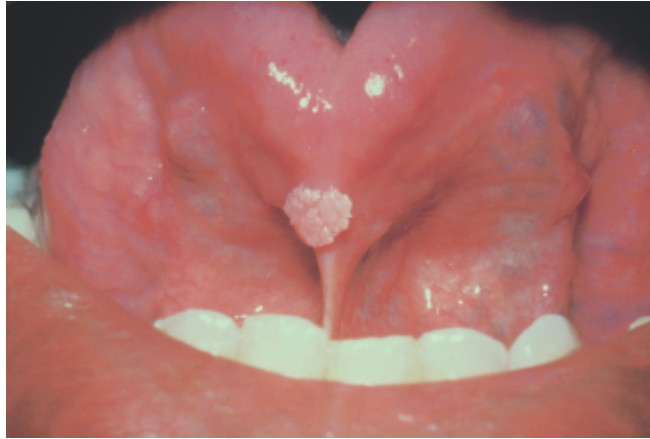

FIGURE 14-15. Carcinoma on the tongue. (Courtesy of the U.S. Department of Veteran's Affairs.)

Pharynx

Visualize the pharynx. With the patient's mouth open but the tongue not protruded, ask the patient to say "ah" or yawn. This action helps you see the posterior pharynx well. Alternatively, you can press a tongue blade firmly down on the midpoint of the arched tongue—back far enough to visualize the pharynx but not so far that you cause gagging. Note the rise of the soft palate—a test of CN X (vagus nerve).

In CN X paralysis, the soft palate fails to rise and the uvula deviates to the opposite side and "points away from the lesion" (Fig. 14-16).

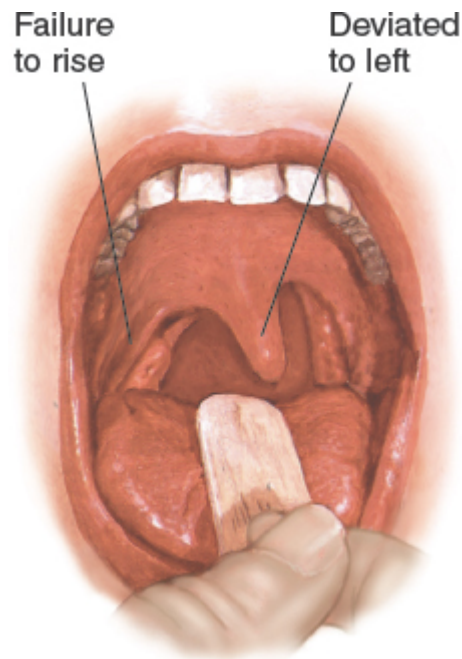

FIGURE 14-16. CN X paralysis with the uvula pointing away from the lesion.

Inspect the soft palate, anterior and posterior pillars, uvula, tonsils, and pharynx. Note their color and symmetry and look for exudate, swelling, ulceration, or tonsillar enlargement.

Asymmetric tonsils, particularly when associated with other symptoms, may signify an underlying pathology such as lymphoma.

If possible, palpate any suspicious area for induration or tenderness. Tonsils have crypts, or deep infoldings of squamous epithelium, where whitish spots of normal exfoliating epithelium may sometimes be seen. The size of the tonsils and any asymmetry should be noted.

Tonsillar exudates with a beefy red uvula are common in streptococcal pharyngitis but warrant rapid antigen-detection testing or throat culture for diagnosis.¹⁸

Discard your tongue blade after use.

RECORDING YOUR FINDINGS

Initially you may use sentences to describe your findings; later you will use phrases. The style in the box contains phrases appropriate for most write-ups.

Recording the Head, Eyes, Ears, Nose, and Throat (HEENT) Examination

HEENT: Head—The skull is normocephalic/atraumatic (NC/AT). Hair with average texture. **Eyes**—Visual acuity 20/20 bilaterally. Sclera white, conjunctiva pink. Pupils are 4 mm constricting to 2 mm, equally round and reactive to light and accommodations. Disc margins sharp; no hemorrhages or exudates, no arteriolar narrowing. **Ears**—Acuity good to whispered voice. Tympanic membranes (TMs) with good cone of light. Weber midline. AC > BC. **Nose**—Nasal mucosa pink, septum midline; no sinus tenderness. **Throat (or Mouth)**—Oral mucosa pink, dentition good, tongue midline, tonsils absent bilaterally, pharynx without exudates or erythema.

Neck—Trachea midline. Neck supple; thyroid isthmus palpable, lobes not felt.

Lymph Nodes—No cervical, axillary, epitrochlear, inguinal adenopathy.

OR

Head—The skull is normocephalic/atraumatic. Frontal balding. **Eyes**—Visual acuity 20/100 bilaterally. Sclera white; conjunctiva injected. Pupils constrict 3 mm to 2 mm, equally round and reactive to light and accommodation. Disc margins sharp; no hemorrhages or exudates. Arteriolar-to-venous ratio (AV ratio) 2:4; no AV nicking. **Ears**—Acuity diminished to whispered voice; intact to spoken voice. TMs clear. **Nose**—Mucosa swollen with erythema and clear drainage. Septum midline. Tender over maxillary sinuses. **Throat**—Oral mucosa pink, dental caries in lower molars,

tongue midline, pharynx erythematous, bilateral tonsils enlarged, no exudates.

Neck—Trachea midline. Neck supple; thyroid isthmus midline, lobes palpable but not enlarged.

Lymph Nodes—Submandibular and anterior cervical lymph nodes tender, 1 cm × 1 cm, rubbery and mobile; no posterior cervical, epitrochlear, axillary, or inguinal lymphadenopathy.

These findings suggest pharyngitis or mild tonsillitis.

HEALTH PROMOTION AND COUNSELING: EVIDENCE AND RECOMMENDATIONS

Important Topics for Health Promotion and Counseling

- Oral health
- Oral and pharyngeal cancer

Oral Health

Clinicians should play an active role in promoting oral health because it is integral to an individual's overall health and well-being. Up to 19% of children aged 5 to 19 years have untreated caries, as do about 91% of adults aged 20 to 64 years. Dental caries among adults aged 35 to 64 years were higher (94% to 97%) compared with adults aged 20 to 34 years (82%). Nearly 19% of those older than age 60 years have no teeth at all (*edentulous*).^{19,20}

Nearly 50% of dentate adults aged 30 years and above have some form of periodontal disease, including 8.9% with severe disease.²¹ Risk factors for periodontal disease include low income, male sex at birth, smoking, diabetes, and poor oral hygiene.

To improve oral health, counsel patients to adopt daily hygiene measures. Use of fluoride-containing toothpastes reduces tooth decay, and brushing and

flossing retard periodontal disease by removing bacterial plaques. Urge patients to seek dental care at least annually to receive the benefits of more specialized preventive care such as scaling, planing of roots, and topical fluorides.

Address diet and tobacco use. As with children, adults should avoid excessive intake of foods high in starches and refined sugars such as sucrose, which enhance attachment and colonization of cariogenic bacteria. Urge patients to avoid use of all tobacco products and to limit alcohol consumption to reduce risk of oral cancer.

Saliva cleanses and lubricates the mouth. Many medications reduce salivary flow, increasing risk for tooth decay, mucositis, and gum disease from xerostomia, especially for older adults. If medications cannot be changed, recommend drinking higher amounts of water and chewing sugarless gum. For those wearing dentures, recommend removal and cleaning each night to reduce bacterial plaque and risk of malodor. Regular massage of the gums relieves soreness and pressure from dentures on the underlying soft tissue.

Oral and Pharyngeal Cancer

More than 50,000 Americans were diagnosed with cancer of the oral cavity and oropharynx in 2018, and more than 10,000 deaths were caused by these cancers.²² Men are two to three times more likely than women to be diagnosed with and die from these cancers. [Tobacco and alcohol account for about 75% of oral cavity cancers.](#)²³ Sexually transmitted human papillomavirus (HPV) infection is an increasingly important cause of oropharyngeal cancers (lesions of the tonsils, oropharynx, and base of tongue), accounting for about 70% of cases.²⁴ Risk for oropharyngeal HPV infection is associated with age (highest prevalence among those 35 to 39 years, 50 to 54 years); male gender; a higher number of sexual partners; sexual behaviors (oral sex); and tobacco and marijuana smoking.²⁵ [The primary screening test for these cancers is a thorough examination of the oral cavity.](#) However, in 2014, the U.S. Preventive Services Task Force concluded that there was insufficient evidence to recommend routinely screening asymptomatic adults for oral cancer (grade I recommendation).²³ The American Dental Association does recommend that patients with a suspicious oral mucosal lesion be promptly referred to a specialist for biopsy evaluation.²⁶

Table 14-1. Abnormalities of the Lips



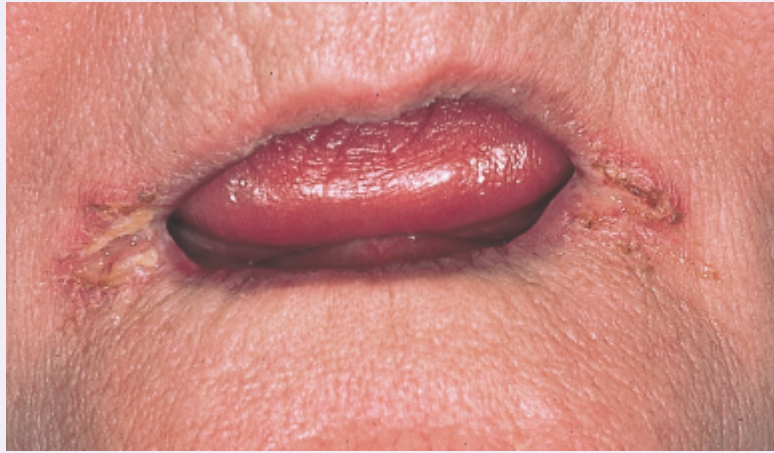

Angular Cheilitis

Angular cheilitis starts with softening of the skin at the angles of the mouth, followed by fissuring. It may be due to nutritional deficiency or, more commonly, overclosure of the mouth, seen in people with no teeth or with ill-fitting dentures. Saliva wets and macerates the infolded skin, often leading to secondary infection with *Candida*, as seen here.



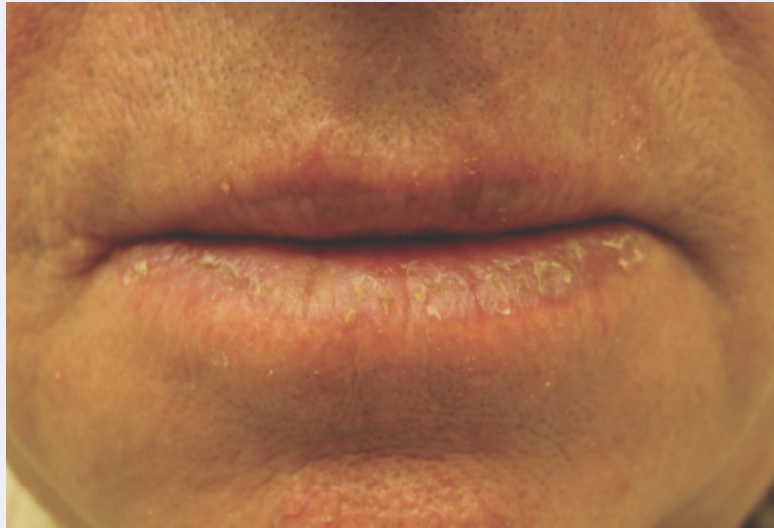

Actinic Cheilitis

Actinic cheilitis is a precancerous condition that results from excessive exposure to sunlight and affects primarily the lower lip. Fair-skinned men who work outdoors are most often affected. The lip loses its normal redness and may become scaly, somewhat thickened, and slightly everted. Solar damage predisposes to squamous cell carcinoma of the lip, so examine these skin lesions carefully.



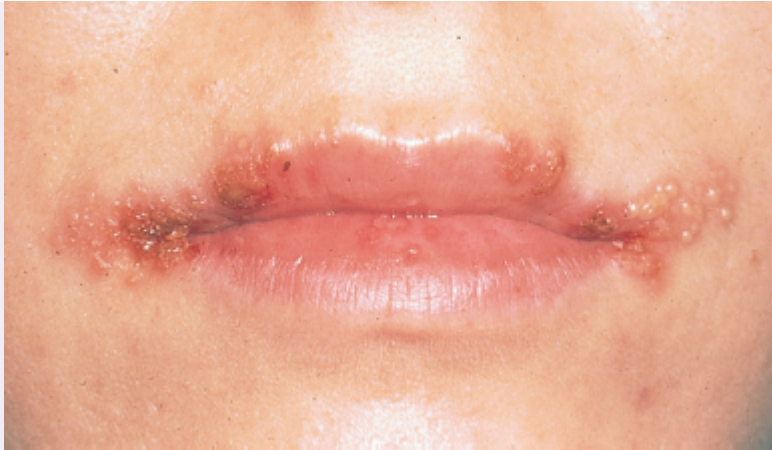

Herpes Simplex (Cold Sore, Fever Blister)

Herpes simplex virus (HSV) produces recurrent and painful vesicular eruptions of the lips and surrounding skin. A small cluster of vesicles first develops. As these break, yellow-brown crusts form. Healing takes 10–14 days. Both new and erupted vesicles are visible here.



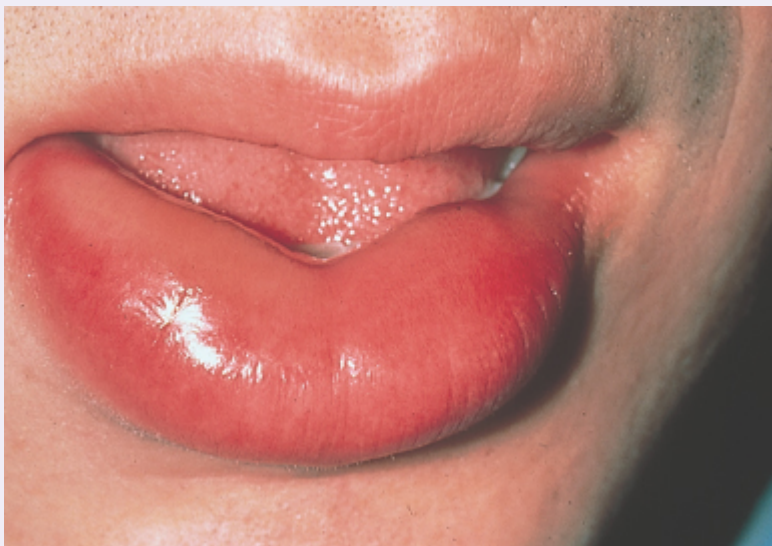

Angioedema

Angioedema is a localized subcutaneous or submucosal swelling caused by leakage of intravascular fluid into interstitial tissue. Two types are common. When vascular permeability is triggered by mast cells in allergic and NSAID reactions, look for associated urticaria and pruritus. These are uncommon in angioedema from bradykinin and complement-derived mediators, the mechanism in ACE-inhibitor reactions. Angioedema is usually benign and resolves within 24–48 hrs. It can be life threatening when it involves the larynx, tongue, or upper airway or develops into anaphylaxis.



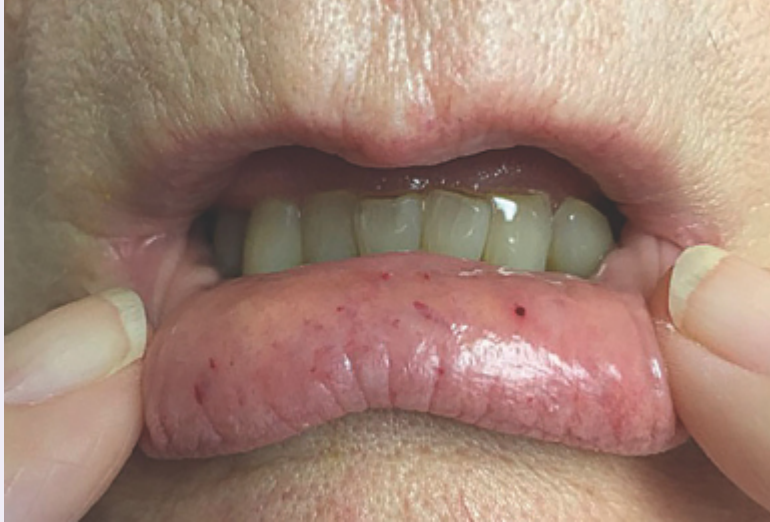

Hereditary Hemorrhagic Telangiectasia (Osler–Weber–Rendu syndrome)

Multiple small red spots on the lips strongly suggest hereditary hemorrhagic telangiectasia, an autosomal dominant endothelial disorder causing vascular fragility and arteriovenous malformations (AVMs). Telangiectasias are also visible on the oral mucosa, nasal septal mucosa, and fingertips. Nosebleeds, gastrointestinal bleeding, and iron deficiency anemia are common. AVMs in the lungs and brain can cause life-threatening hemorrhage and embolic disease.



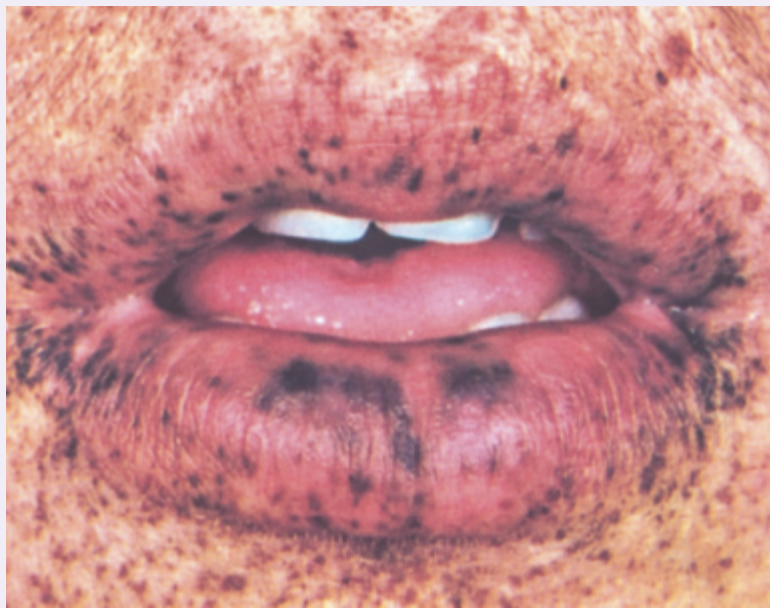

Peutz–Jeghers Syndrome

Look for prominent small brown pigmented spots in the dermal layer of the lips, buccal mucosa, and perioral area. These spots may also appear on the hands and feet. In this autosomal dominant syndrome, these characteristic skin changes accompany numerous intestinal polyps. The risk of gastrointestinal and other cancers ranges from 40–90%. Note that these spots rarely appear around the nose and mouth.



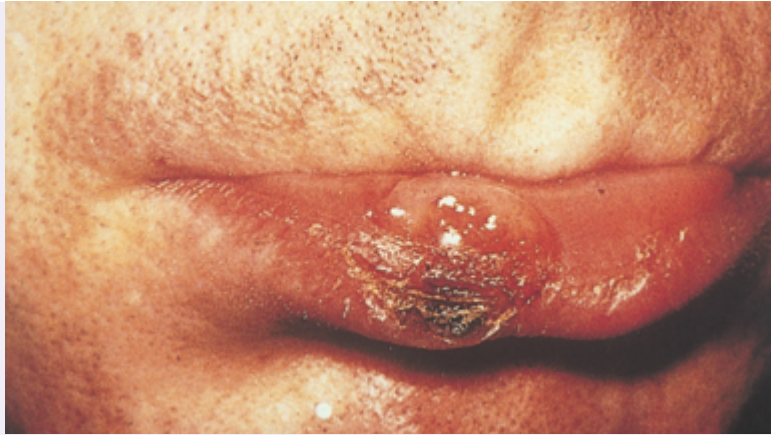

Chancre of Primary Syphilis

This ulcerated papule with an indurated edge usually appears after 3–6 wks of incubating infection from the spirochete *Treponema pallidum*. These lesions may resemble a carcinoma or crusted cold sore. Similar primary lesions are common in the pharynx, anus, and vagina but may escape detection since they are painless, nonsuppurative, and usually heal spontaneously in 3–6 wks. Wear gloves during palpation since these chancres are infectious.



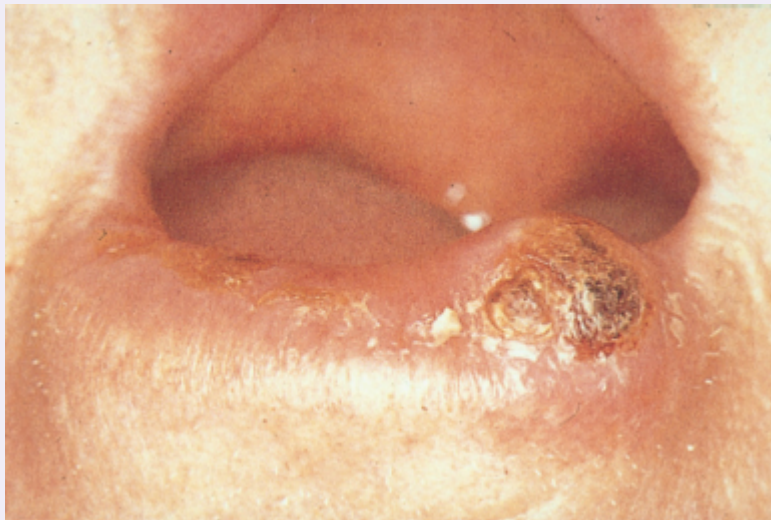

Carcinoma of the Lip

Like actinic cheilitis, squamous cell carcinoma usually affects the lower lip. It may appear as a scaly plaque, as an ulcer with or without a crust, or as a nodular lesion, as illustrated here. Fair skin and prolonged exposure to the sun are common risk factors.

Sources of photos: Angular Cheilitis, Herpes Simplex, Angioedema—Neville BW et al. *Color Atlas of Clinical Oral Pathology*. Lea & Febiger; 1991; Actinic Cheilitis—Langlais RP, Miller CS. *Color Atlas of Common Oral Diseases*. Lea & Febiger; 1992. Used with permission; Hereditary Hemorrhagic Telangiectasia—Mansoor N. *Frameworks for Internal Medicine*. Wolters Kluwer; 2019, Figure 40-2; Peutz-Jeghers Syndrome—Robinson HBG,

Miller AS. Colby, Kerr, and Robinson's Color Atlas of Oral Pathology. 5th ed. JB Lippincott; 1990; Chancre of Syphilis—Reprinted from Wisdom A. A Colour Atlas of Sexually Transmitted Diseases. 2nd ed. Wolfe Medical Publications; 1989. Copyright © 1989 Elsevier. With permission; Carcinoma of the Lip—Reprinted from Tyldesley WR. A Colour Atlas of Orofacial Diseases. 2nd ed. Wolfe Medical Publications; 1991. Copyright © 1991 Elsevier. With permission.

Table 14-2. Findings in the Pharynx, Palate, and Oral Mucosa



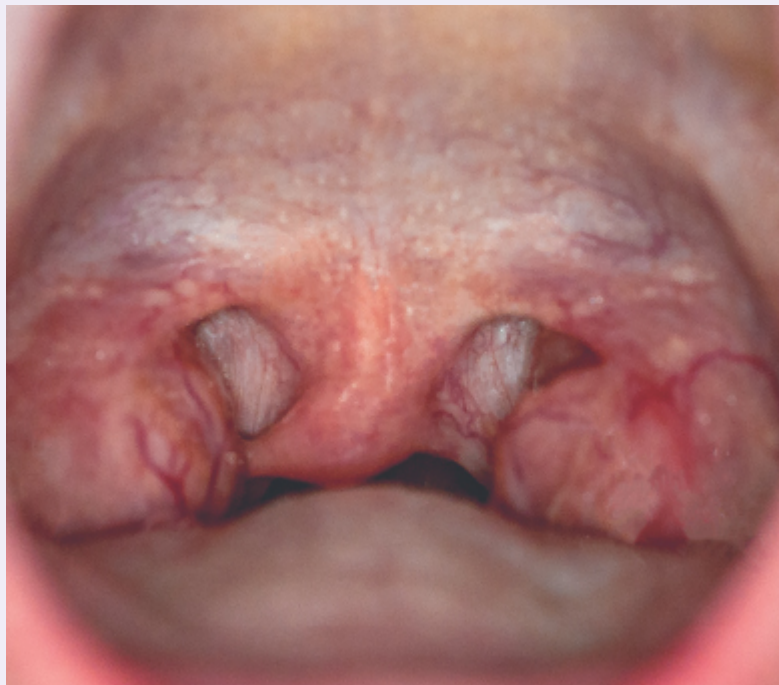

Large Normal Tonsils

Normal tonsils may be large without being infected, especially in children. They may protrude medially beyond the pillars and even to the midline. Here they slightly obscure the pharynx. Their color is pink.



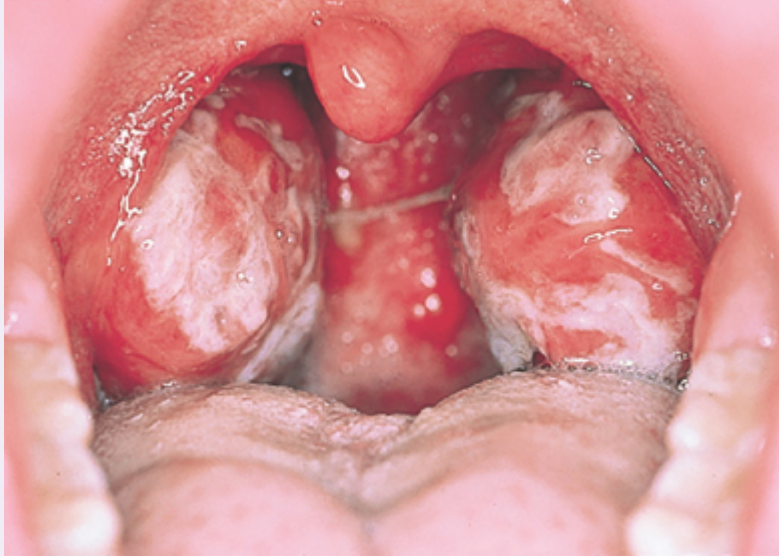

Exudative Tonsillitis

This red throat has thick white exudates on the tonsils. This, together with fever and enlarged cervical nodes, increases the probability of *group A streptococcal infection* or *infectious mononucleosis*. Anterior cervical lymph nodes are usually enlarged in the former, posterior nodes in the latter.



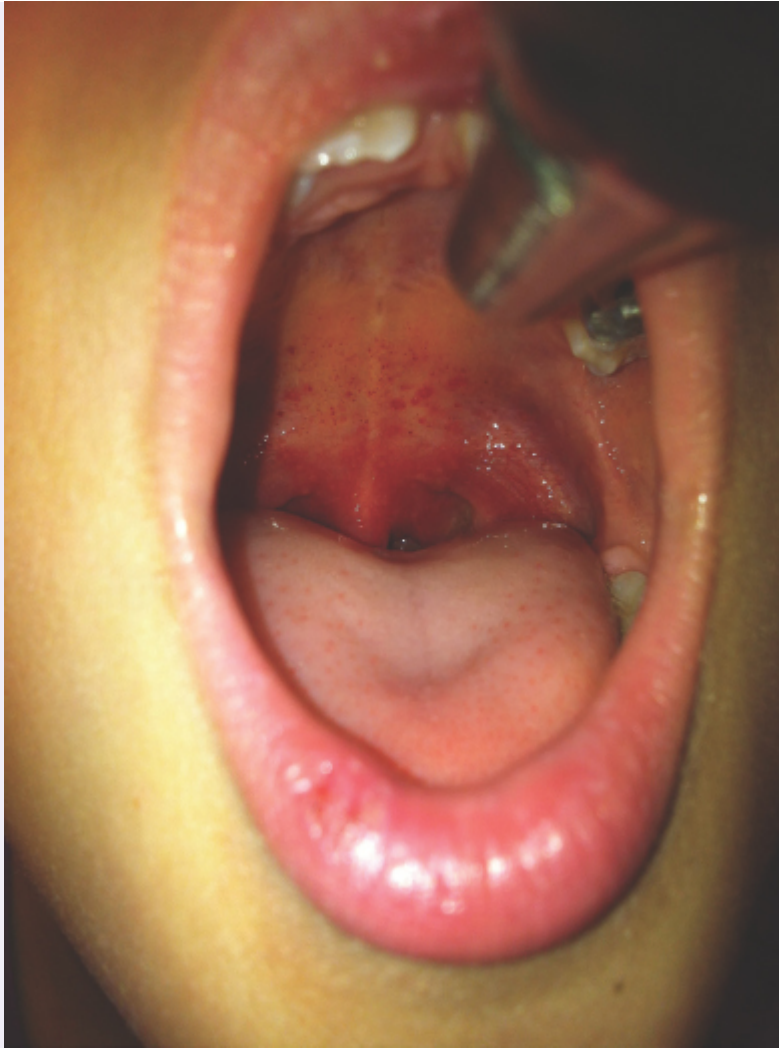

Pharyngitis

This photo shows a reddened throat without exudate. Redness and vascularity of the pillars and uvula are mild to moderate.



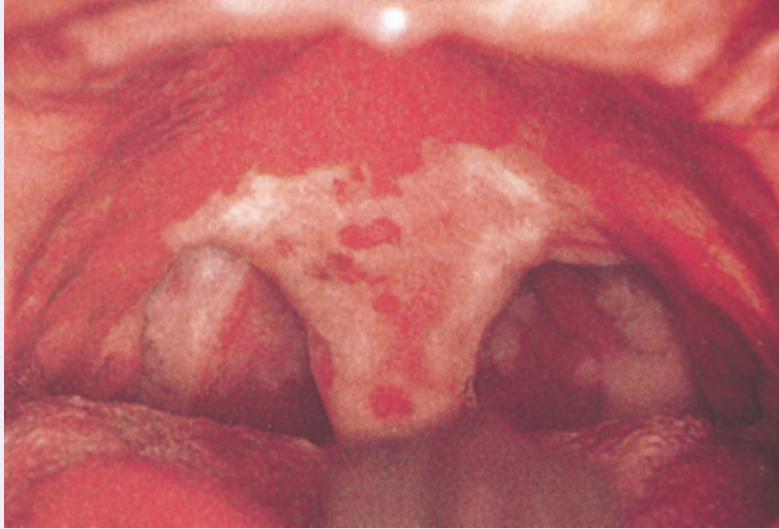

Diphtheria

Diphtheria, an acute infection caused by *Corynebacterium diphtheriae*, is now rare but still important. Prompt diagnosis may lead to life-saving treatment. The throat is dull red, and a gray exudate (pseudomembrane) is present on the uvula, pharynx, and tongue. The airway may become obstructed. Prompt diagnosis may lead to life-saving treatment.



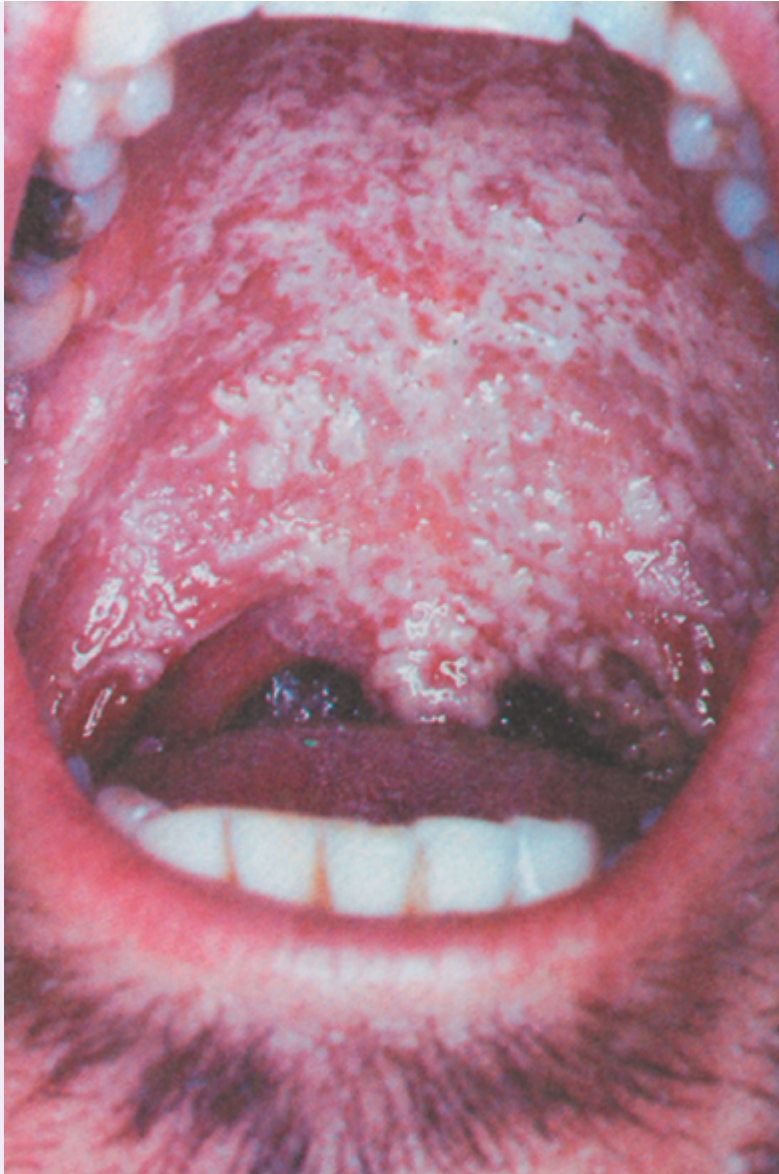

Thrush on the Palate (Candidiasis)

Thrush is a yeast infection from *Candida* species. Shown here on the palate, it may appear as cream-colored or bluish white pseudomembranous patches on the tongue, mouth, or pharynx (see p. 968). Thick, white plaques are somewhat adherent to the underlying mucosa. Predisposing factors include prolonged treatment with antibiotics or corticosteroids and immunocompromised status.



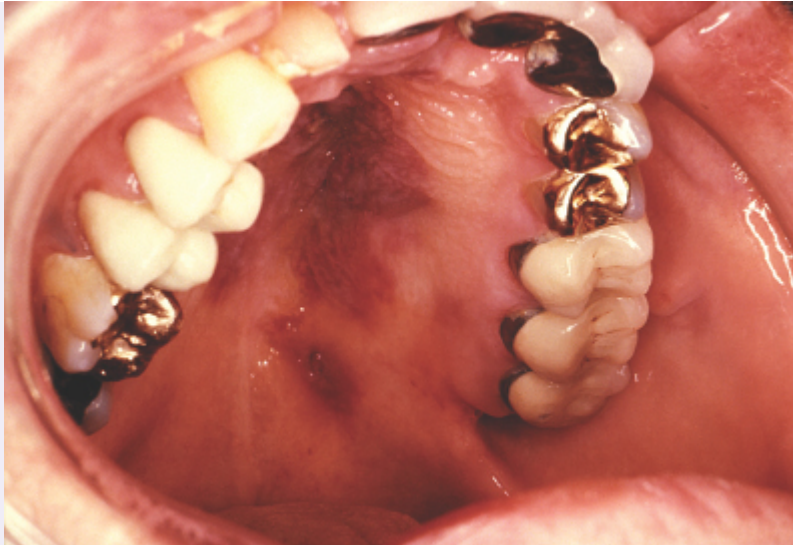

Kaposi Sarcoma in AIDS

The deep purple color of these lesions suggests Kaposi sarcoma (KS), a low-grade vascular tumor associated with human herpesvirus 8 (HHV-8). These nontender lesions may be raised or flat. About a third of patients with KS have lesions in the oral cavity; other affected sites are the gastrointestinal tract and the lungs.



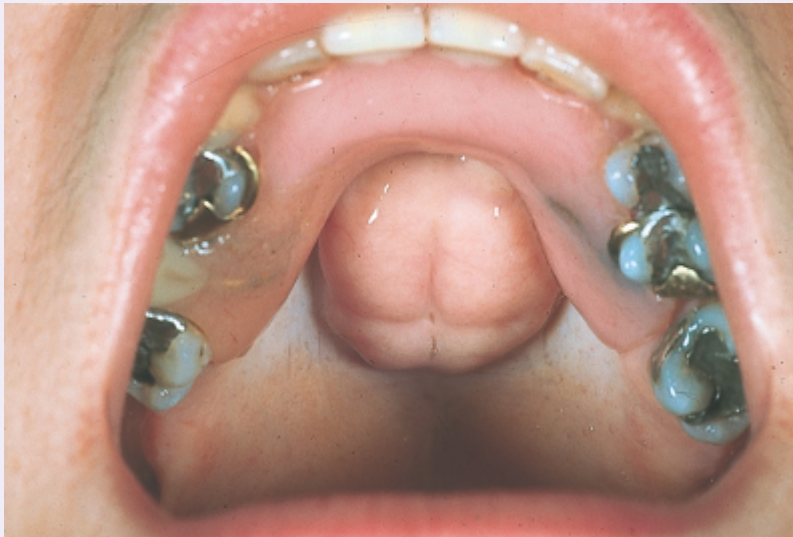

Torus Palatinus

A torus palatinus is a midline bony growth in the hard palate that is fairly common in adults. Its size and lobulation vary. Although alarming at first glance, it is harmless. In this example, an upper denture has been fitted around the torus.



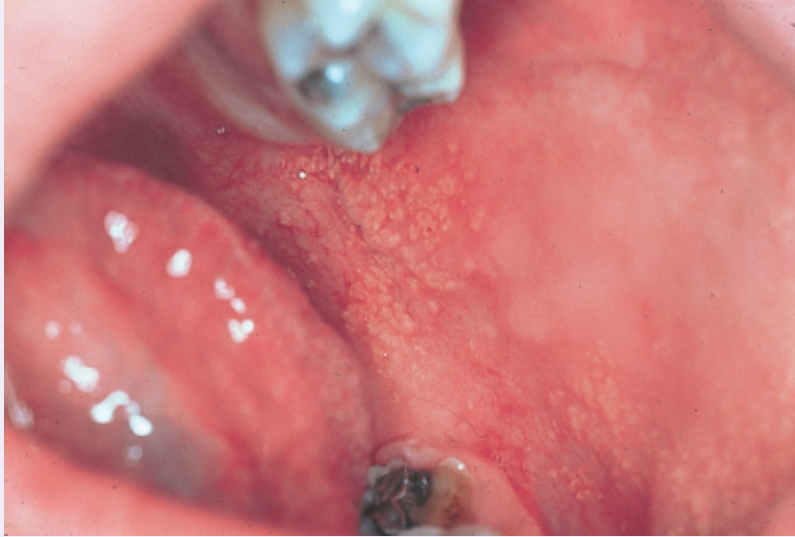

Fordyce Spots (*Fordyce Granules*)

Fordyce spots are normal sebaceous glands that appear as small yellowish spots in the buccal mucosa or on the lips. Here they are seen best anterior to the tongue and lower jaw. These spots are usually not numerous.



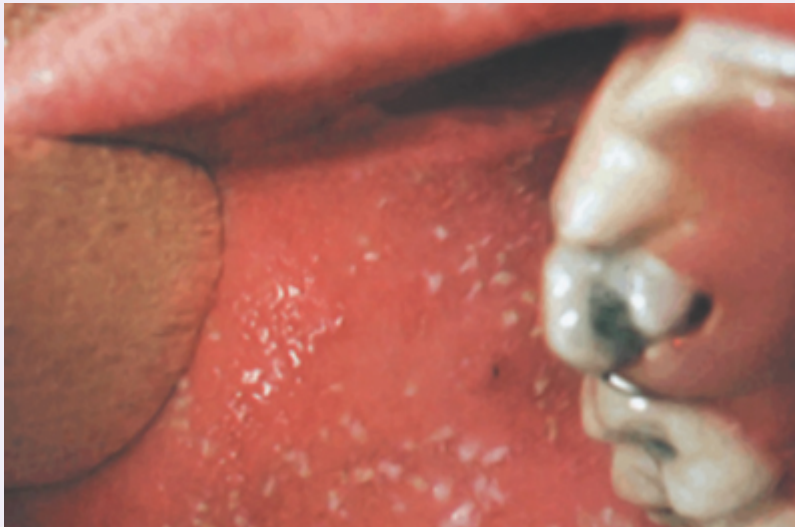

Koplik Spots

Koplik spots are an early sign of measles (*rubeola*). Search for small white specks that resemble grains of salt on a red background. They usually appear on the buccal mucosa near the first and second molars. In this photo, look also in the upper third of the mucosa. The rash of measles appears within a day.



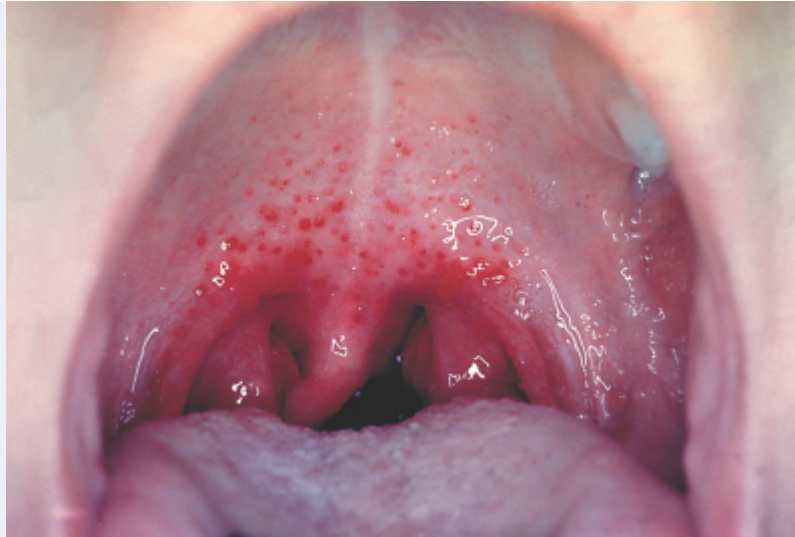

Petechiae

Petechiae are small red spots caused by blood that escapes from capillaries into the tissues. Petechiae in the buccal mucosa, as shown, are often caused by accidentally biting the cheek. Oral petechiae may be due to infection or decreased platelets, and trauma.



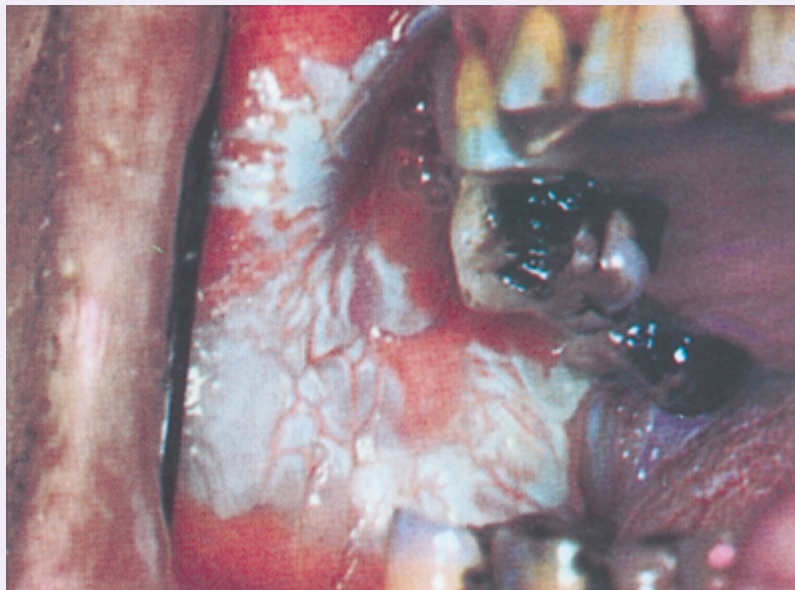

Leukoplakia

A thickened white patch (*leukoplakia*) may occur anywhere in the oral mucosa. The extensive example shown on this buccal mucosa resulted from frequent chewing of tobacco, a local irritant. This benign reactive process of the squamous epithelium may lead to cancer and should be biopsied. Another risk factor is human *papillomavirus* infection.

Sources of photos: Large Normal Tonsils—Moore KL et al. *Essential Clinical Anatomy*. 5th ed. Wolters Kluwer; 2015, Figure 9-23A; Exudative Tonsillitis—Hatfield NT, Kincheloe C.

Introductory Maternity & Pediatric Nursing. 4th ed. Wolters Kluwer; 2018, Figure 41-12; Pharyngitis—Courtesy of Naline Lai, MD; Diphtheria—Harnisch JP et al. *Ann Intern Med*. 1989;111(1):71–82. Copyright © 1989 American College of Physicians. All Rights Reserved. Reprinted with the permission of American College of Physicians, Inc.; Thrush on the Palate (Candidiasis)—Engleberg NC et al. *Schaechter's Mechanisms of Microbial Disease*. 5th ed. Wolters Kluwer; 2013, Figure 48-2; Kaposi Sarcoma in AIDS—From the Centers for Disease Control Public Health Image Library, photo credit Sol Silverman, Jr., DDS; ID #6071; Fordyce Spots—Neville BW et al. *Color Atlas of Clinical Oral Pathology*. Lea & Febiger; 1991; Koplik Spots—Harvey RA, Cornelissen CN. *Microbiology*. 3rd ed. Wolters Kluwer Health/Lippincott Williams & Wilkins; 2013:313; Petechiae—From the Centers for Disease Control Public Health Image Library, photo credit Heinz F. Eichenwald, MD; ID #3185; Leukoplakia—Robinson HBG, Miller AS. *Colby, Kerr, and Robinson's Color Atlas of Oral Pathology*. 5th ed. JB Lippincott; 1990.

Table 14-3. Findings in the Gums and Teeth



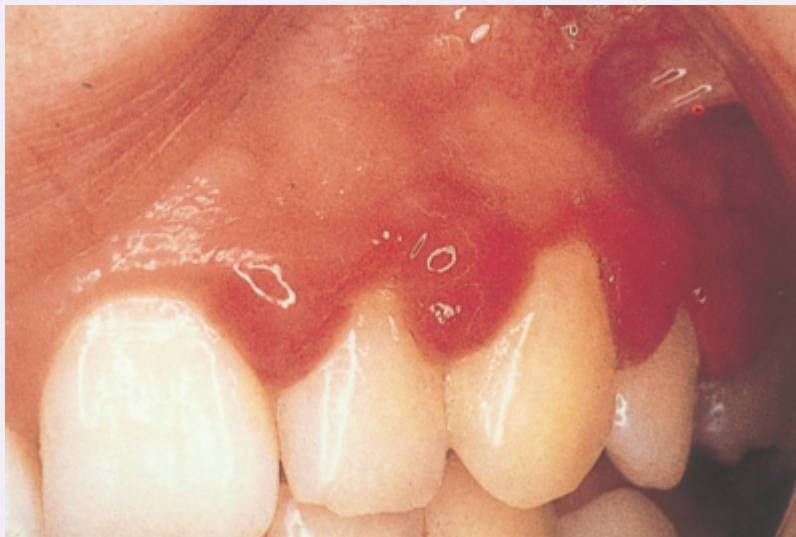

Marginal Gingivitis

Marginal gingivitis is common during adolescence, early adulthood, and pregnancy. The gingival margins are reddened and swollen, and the interdental papillae are blunted, swollen, and red. Brushing the teeth often makes the gums bleed. *Plaque*—the soft white film of salivary salts, protein, and bacteria that covers the teeth and leads to gingivitis—is not readily visible.



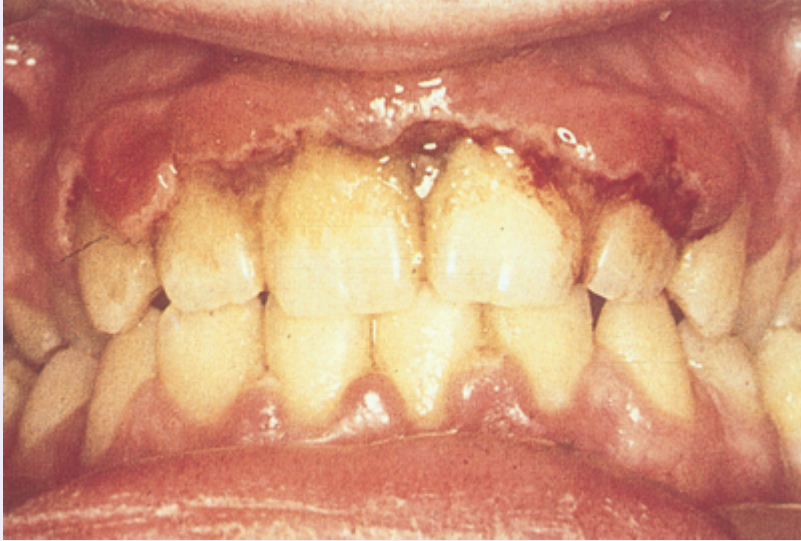

Acute Necrotizing Ulcerative Gingivitis

This uncommon form of gingivitis occurs suddenly in adolescents and young adults and is accompanied by fever, malaise, and enlarged lymph nodes. Ulcers develop in the interdental papillae. Then the destructive (necrotizing) process spreads along the gum margins, where a grayish pseudomembrane develops. The red, painful gums bleed easily; the breath is foul.



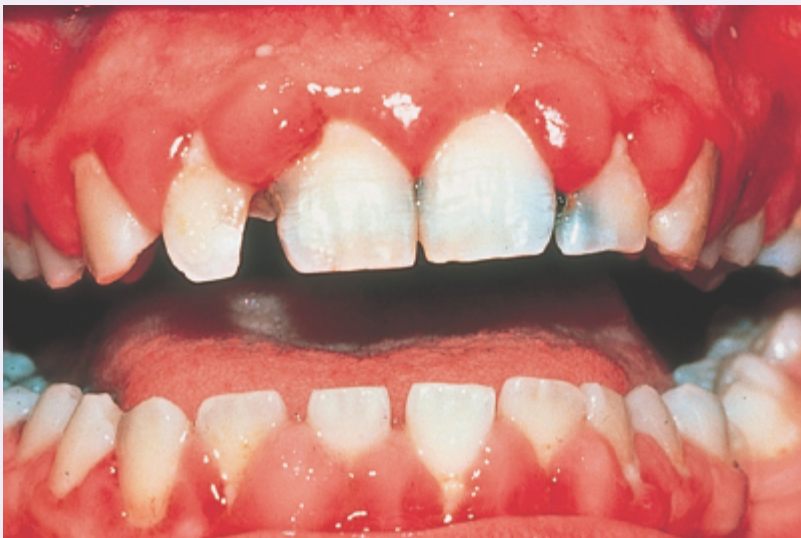

Gingival Hyperplasia

Gums enlarged by hyperplasia are swollen into heaped-up masses that may even cover the teeth. The redness of inflammation may coexist, as in this example. Causes include phenytoin therapy (as in this case), puberty, pregnancy, and leukemia.



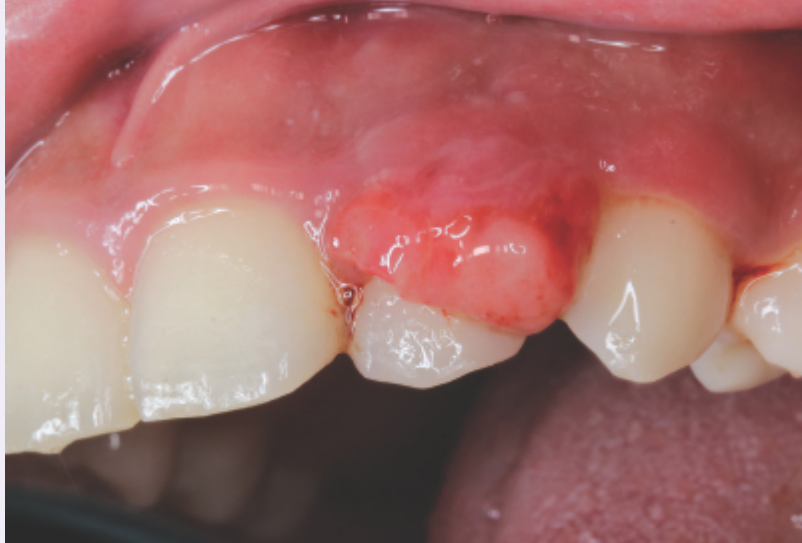

Pregnancy Tumor (Pregnancy Epulis or Pyogenic Granuloma)

Red purple papules of granulation tissue form in the gingival interdental papillae, in the nasal cavity, and sometimes on the fingers. They are red, soft, painless, and usually bleed easily. They occur in 1–5% of pregnancies and usually regress after delivery. Note the accompanying gingivitis.



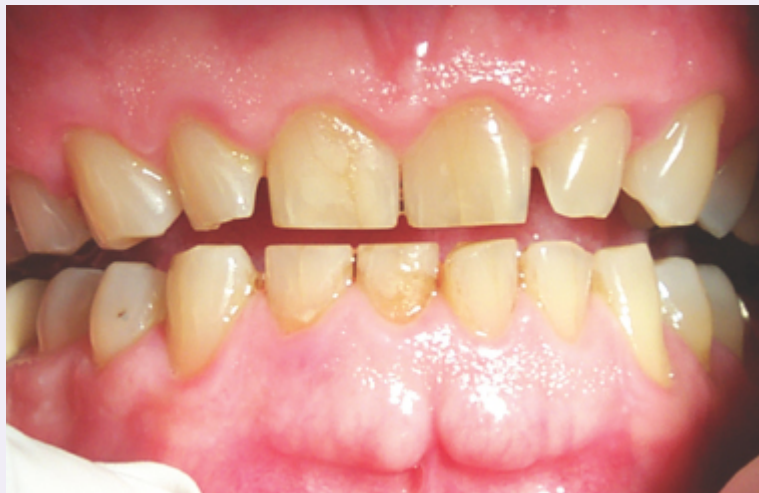

Attrition of Teeth; Recession of Gums

In many older adults, the chewing surfaces of the teeth are worn down by repetitive use so that the yellow-brown dentin becomes exposed—a process called *attrition*. *Recession of the gums*, which exposes the roots of the teeth may occur, giving a “long in the tooth” appearance.



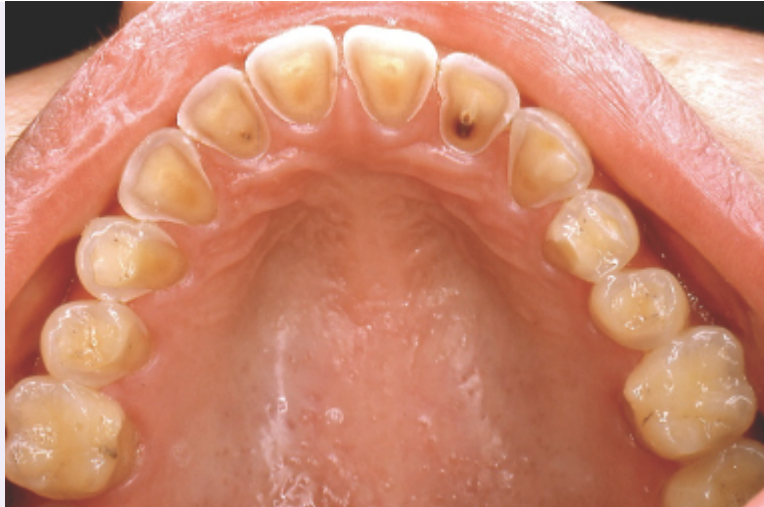

Erosion of Teeth

Severe erosion is evident on the lingual surfaces of these maxillary teeth, especially the anterior teeth exposing the yellow-brown dentin. This pattern of tooth destruction typically results from recurrent regurgitation of stomach contents as in bulimia and in persons with severe acid reflux.



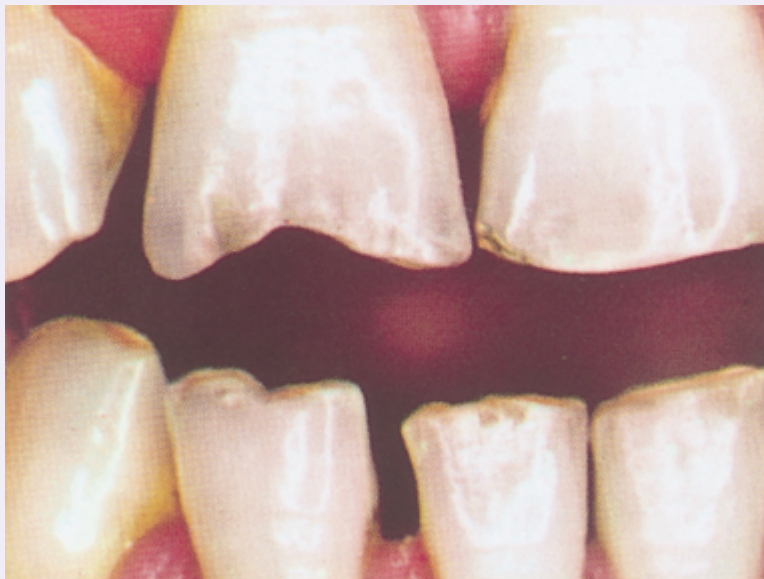

Abrasion of Teeth with Notching

The biting surface of the teeth may become abraded or notched by recurrent trauma, such as holding nails or opening bobby pins between the teeth. Unlike Hutchinson teeth, the sides of these teeth show normal contours; size and spacing of the teeth are unaffected.

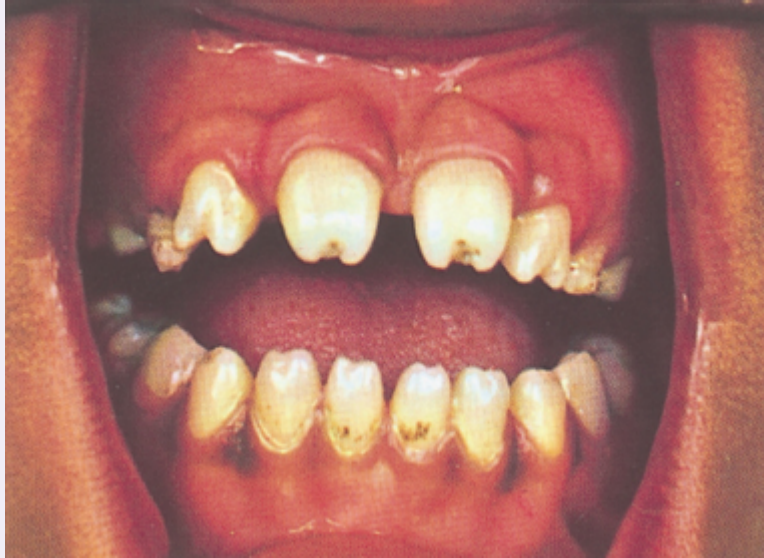

Hutchinson Teeth in Congenital Syphilis

Hutchinson teeth are smaller and more widely spaced than normal and are notched on their biting surfaces. The sides of the teeth taper toward the biting edges. The upper central incisors of the permanent (not the deciduous) teeth are most often affected. These teeth are a sign of congenital syphilis.

Sources of photos: Marginal Gingivitis, Acute Necrotizing Ulcerative Gingivitis—Reprinted from Tyldesley WR. A Colour Atlas of Orofacial Diseases. 2nd ed. Wolfe Medical Publications; 1991. Copyright © 1991 Elsevier. With permission; Gingival Hyperplasia—Courtesy of Dr. James Cottone; Pregnancy Tumor—Shutterstock photo by Kasama Kanpittaya; Attrition of Teeth—DeLong L, Burkhart N. General and Oral Pathology for the Dental Hygienist. 2nd ed. Wolters Kluwer; 2013, [Figure 21-1](#); Erosion of Teeth—Timby BK, Smith NE. Introductory Medical-Surgical Nursing. 12th ed. Wolters Kluwer; 2018, Fig. 70-2B; Abrasion of Teeth, Hutchinson Teeth—Robinson HBG, Miller AS. Colby, Kerr, and Robinson's Color Atlas of Oral Pathology. 5th ed. JB Lippincott; 1990.

Table 14-4. Findings in or under the Tongue



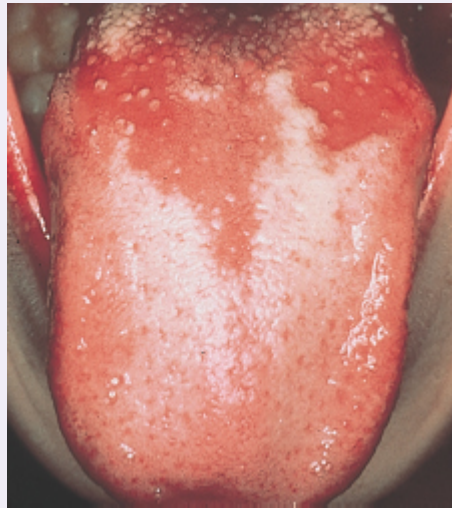

Geographic Tongue. In this benign condition, the dorsum shows scattered smooth red areas denuded of papillae. Together with the normal rough and coated areas, they give a map-like pattern that changes over time.



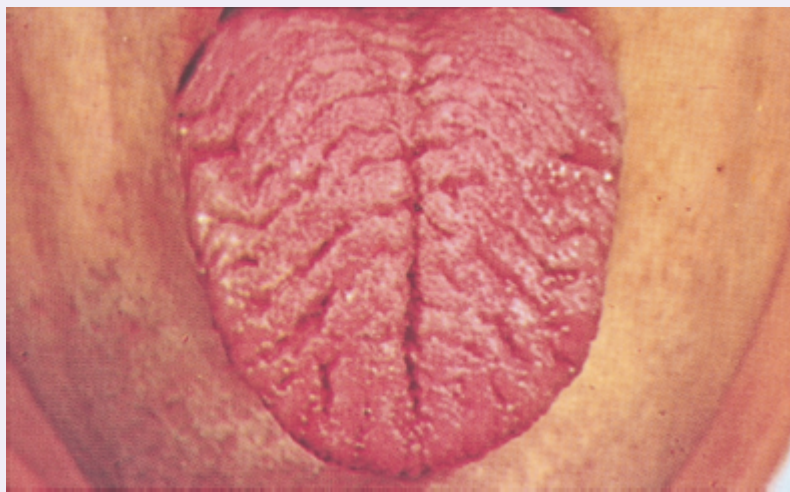

Fissured Tongue. Fissures appear with increasing age, sometimes termed *furrowed tongue*. Food debris may accumulate in the crevices and become irritating, but a fissured tongue is benign.



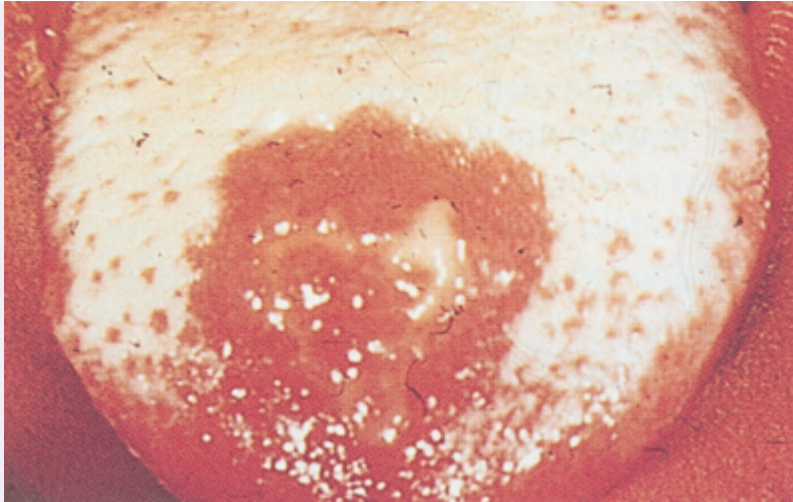

Candidiasis. Note the thick white coating from *Candida* infection. The raw red surface is where the coat was scraped off. Infection may also occur without the white coating. It is seen in immunosuppression from chemotherapy or prednisone therapy.



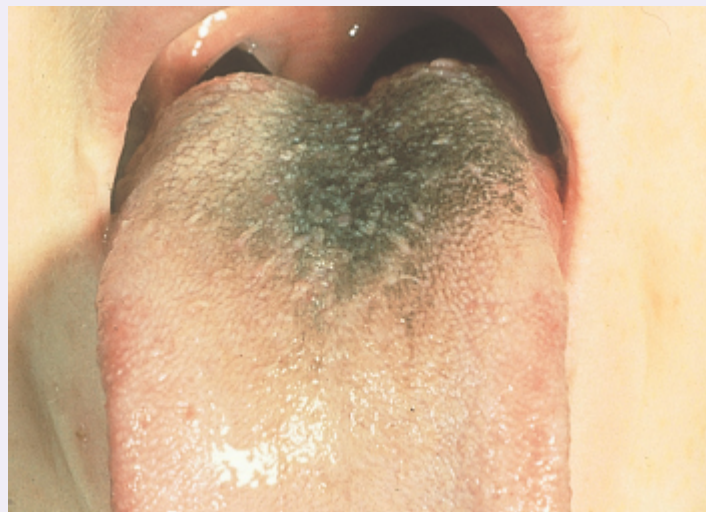

Black Hairy Tongue. Note the "hairy" yellowish to brown and black hypertrophied and elongated papillae on the tongue's dorsum. This benign condition is associated with *Candida* and bacterial overgrowth, antibiotic therapy, and poor dental hygiene. It also may occur spontaneously.



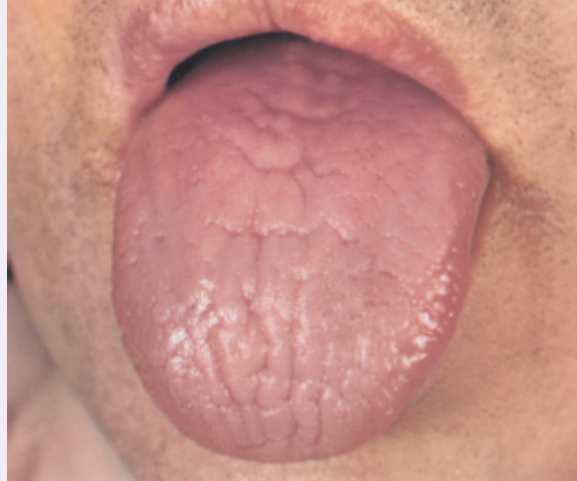

Smooth Tongue (*Atrophic Glossitis*). A smooth and often sore tongue that has lost its papillae, sometimes just in patches, suggests a deficiency in riboflavin, niacin, folic acid, vitamin B₁₂, pyridoxine, or iron, or treatment with chemotherapy.



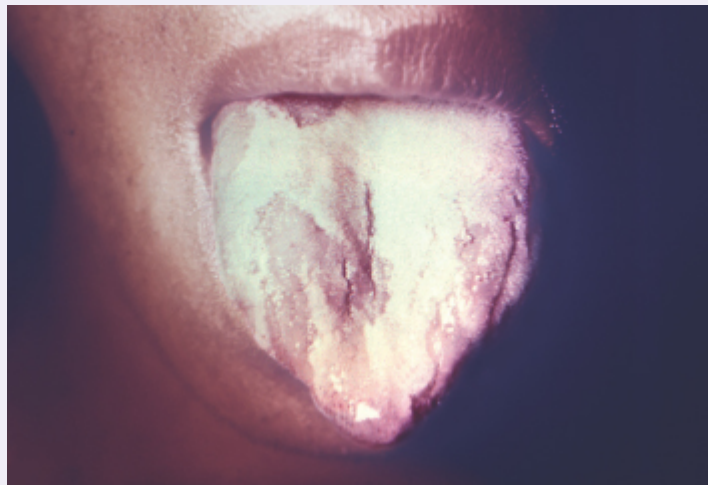

Oral Hairy Leukoplakia. These whitish raised asymptomatic plaques with a feathery or corrugated pattern occur most often on the sides of the tongue. Unlike candidiasis, these areas cannot be scraped off. This condition is caused by Epstein–Barr virus infection and is seen in HIV and AIDS infection.



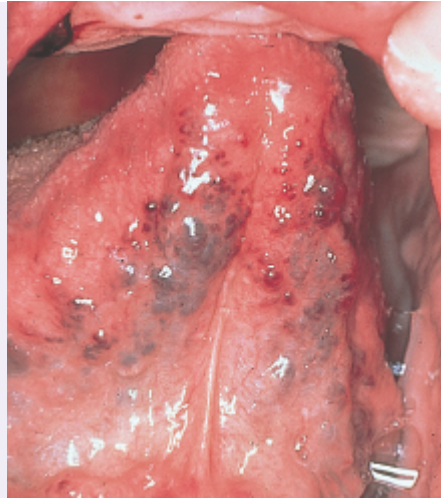

Varicose Veins. Small purplish or blue-black round swellings appear under the tongue with age. These dilatations of the lingual veins have no clinical significance.



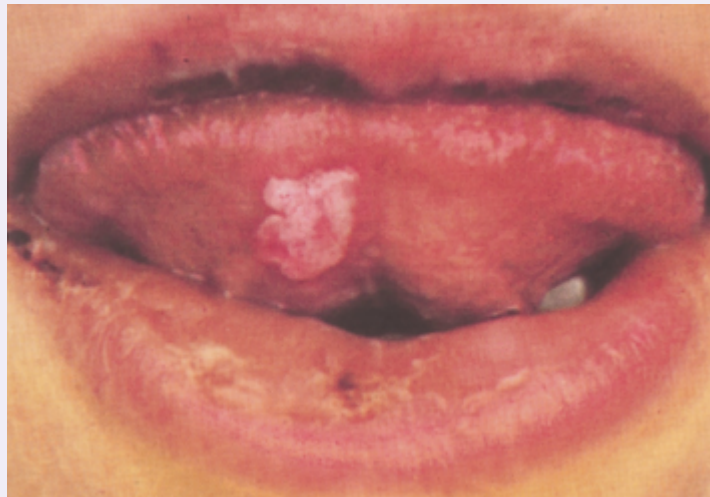

Mucous Patch of Syphilis. This painless lesion of secondary syphilis is highly infectious. It is slightly raised, oval, and covered by a grayish membrane. It may be multiple and occur elsewhere in the mouth.



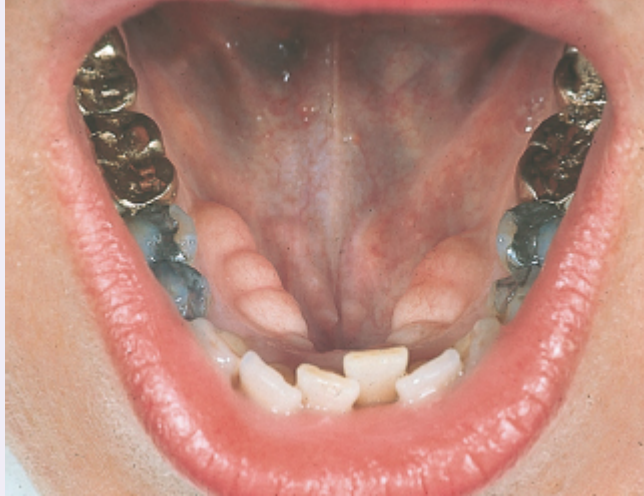

Tori Mandibularis. Rounded bony growths on the inner surfaces of the mandible are typically bilateral, asymptomatic, and harmless.



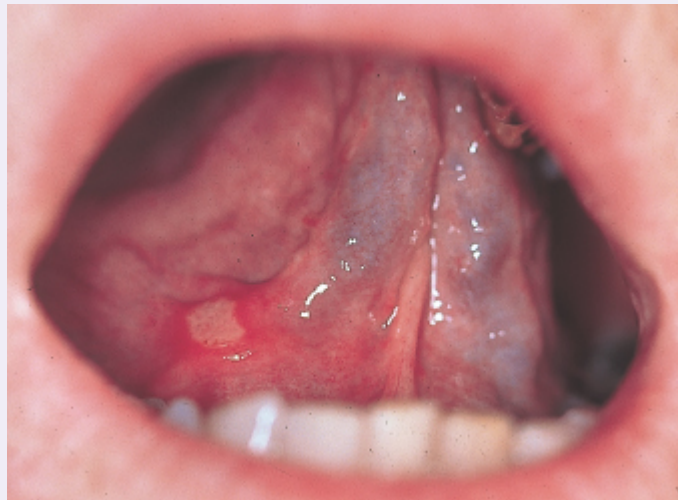

Aphthous Ulcer (Canker Sore). A painful, shallow whitish-gray oval ulceration surrounded by a halo of reddened mucosa. It may be single or multiple and may also occur on the gingiva and oral mucosa. It heals in 7–10 days, but may recur, as in Behçet disease.



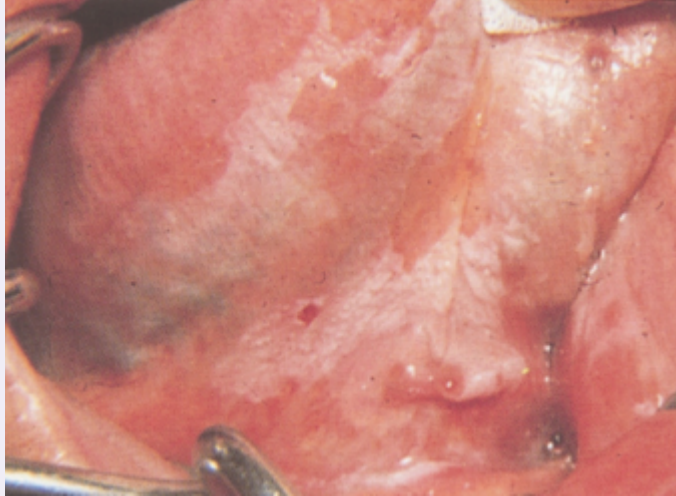

Leukoplakia. With this persisting painless white patch in the oral mucosa, the undersurface of the tongue appears painted white. Patches of any size raise the possibility of squamous cell carcinoma and require biopsy.



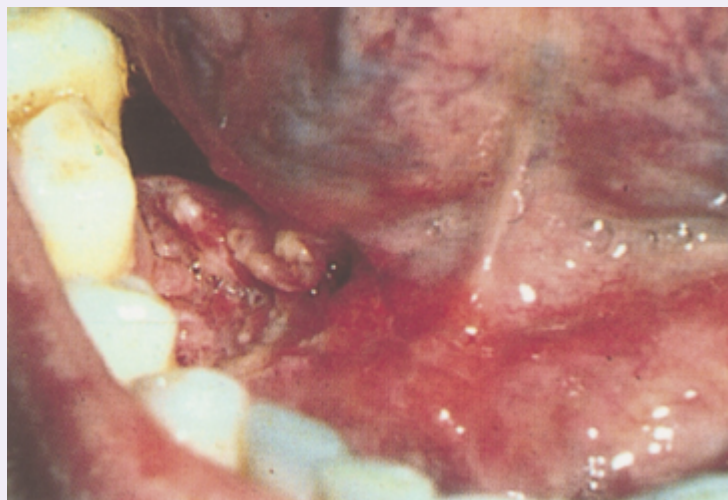

Carcinoma, Floor of the Mouth. This ulcerated lesion is in a common location for carcinoma. Medially, note the reddened area of mucosa, called *erythroplakia*, which is suspicious for malignancy and should be biopsied.

Sources of photos: Fissured Tongue, Candidiasis, Mucous Patch, Leukoplakia, Carcinoma—Robinson HBG, Miller AS. Colby, Kerr, and Robinson's Color Atlas of Oral Pathology. 5th ed. JB Lippincott; 1990; Smooth Tongue—Jensen S. Nursing Health Assessment: A Best Practice Approach. 3rd ed. Wolters Kluwer; 2019, Figure 15-25; Geographic Tongue—From the Centers for Disease Control Public Health Image Library; ID #16520; Oral Hairy Leukoplakia—From the Centers for Disease Control Public Health Image Library, photo credit Sol Silverman, Jr., DDS; ID #6061; Varicose Veins—Neville B et al. Color Atlas of Clinical Oral Pathology. Lea & Febiger; 1991.

REFERENCES

1. Randel A; Infectious Disease Society of America. IDSA updates guideline for managing group A streptococcal pharyngitis. *Am Fam Physician*. 2013;88(5):338–340.
2. Shulman ST, Bisno AL, Clegg HW, et al. Clinical practice guideline for the diagnosis and management of group A streptococcal pharyngitis: 2012 update by the Infectious Diseases Society of America. *Clin Infect Dis*. 2012;55(10):1279–1282.
3. Wessels MR. Clinical practice. Streptococcal pharyngitis. *N Engl J Med*. 2011;364(7):648–655.
4. Willis BH, Hyde CJ. What is the test's accuracy in my practice population? Tailored meta-analysis provides a plausible estimate. *J Clin Epidemiol*. 2015;68(8):847–854.
5. Cooper L, Qusteded RA. Hoarseness: an approach for the general practitioner. *Aust Fam Physician*. 2016;45(6):378–381.
6. Stachler RJ, Francis DO, Schwartz SR, et al. Clinical practice guideline: hoarseness (dysphonia) (Update). *Otolaryngol Head Neck Surg*. 2018;158(1_Suppl):S1–S42.
7. Scully C, el-Maaytah M, Porter SR, et al. Breath odor: etiopathogenesis, assessment and management. *Eur J Oral Sci*. 1997;105(4):287–293.
8. Scully C. Halitosis. *BMJ Clin Evid*. 2014;2014:1305.
9. Kapoor U, Sharma G, Juneja M, et al. Halitosis: current concepts on etiology, diagnosis and management. *Eur J Dent*. 2016;10(2):292–300.
10. Özen ME, Aydin M. Subjective halitosis: definition and classification. *J N J Dent Assoc*. 2015;86(4):20–24.
11. Lucas PW, van Casteren A. The wear and tear of teeth. *Med Princ Pract*. 2015;24(Suppl 1):3–13.
12. Brosnan MG, Natarajan AK, Campbell JM, et al. Management of the pulp in primary teeth—an update. *N Z Dent J*. 2014;110(4):119–123.
13. Nair DR, Pruthy R, Pawar U, et al. Oral cancer: premalignant conditions and screening—an update. *J Cancer Res Ther*. 2012;8(Suppl 1):S57–S66.
14. Brocklehurst P, Kujan O, O'Malley LA, et al. Screening programmes for the early detection and prevention of oral cancer. *Cochrane Database Syst Rev*. 2013;(11):CD004150.
15. Messadi DV. Diagnostic aids for detection of oral precancerous conditions. *Int J Oral Sci*. 2013;5(3):59–65.
16. Hunter KD, Yeoman CM. An update on the clinical pathology of oral precancer and cancer. *Dent Update*. 2013;40:120–122, 125–126.
17. Mangold AR, Torgerson RR, Rogers RS 3rd. Diseases of the tongue. *Clin Dermatol*. 2016;34:458–469.
18. Weber R. Pharyngitis. *Prim Care*. 2014;41(1):91–98.
19. National Center for Health Statistics. Health. *United States, 2016: With Chartbook on Long-Term Trends in Health*. Hyattsville, MD: U.S. Department of Health and Human Services; 2017.
20. Centers for Disease Control and Prevention. Oral health for adults. Updated January 2015. Available at http://www.cdc.gov/oralhealth/children_adults/adults.htm. Accessed July 2, 2018.

21. Eke PI, Dye BA, Wei L, et al. Update on prevalence of periodontitis in adults in the United States: NHANES 2009 to 2012. *J Periodontol*. 2015;86(5):611–622.
22. Siegel RL, Miller KD, Jemal A. Cancer statistics, 2018. *CA Cancer J Clin*. 2018;68(1):7–30.
23. Moyer VA; U.S. Preventive Services Task Force. Screening for oral cancer: U.S. Preventive Services Task Force recommendation statement. *Ann Intern Med*. 2014;160(1):55–60.
24. Centers for Disease Control and Prevention. HPV and oropharyngeal cancer. Available at https://www.cdc.gov/cancer/hpv/basic_info/hpv_oropharyngeal.htm. Accessed June 3, 2018.
25. Sonawane K, Suk R, Chiao EY, et al. Oral human papillomavirus infection: differences in prevalence between sexes and concordance with genital human papillomavirus infection, NHANES 2011 to 2014. *Ann Intern Med*. 2017;167(10):714–724.
26. Lingen MW, Abt E, Agrawal N, et al. Evidence-based clinical practice guideline for the evaluation of potentially malignant disorders in the oral cavity: a report of the American Dental Association. *J Am Dent Assoc*. 2017;148(10):712–727 e10.

CHAPTER 15

Thorax and Lungs

The Bates' suite offers these additional resources to enhance learning and facilitate understanding of this chapter:

- *Bates' Pocket Guide to Physical Examination and History Taking*, 9th edition
- *Bates' Visual Guide to Physical Examination* (Vol. 9: Thorax and Lungs)
- thePoint online resources, for students and instructors:
<http://thepoint.lww.com>

ANATOMY AND PHYSIOLOGY

The thorax is bounded anteriorly by the sternum and the ribs, laterally by the ribs, and posteriorly by the ribs and the thoracic spine. The superior boundary of the thorax comprises the clavicles and the neck tissues. Inferiorly, it is bounded by the diaphragm. The thorax encloses the major visceral organs—lungs and heart—and mechanically powers the work of breathing. Study the *anatomy of the chest wall*, identifying the structures illustrated (Fig. 15-1). Note that the number of the intercostal space between two ribs is the same number as the rib above it.

Locating Findings on the Chest

Describe chest findings in two dimensions: along the vertical axis and around the circumference of the chest.

Vertical Axis.

To locate findings in the thorax, learn to count the ribs and intercostal spaces (Fig. 15-2). Place your finger in the hollow curve of the suprasternal notch, then move it down approximately 5 cm to the horizontal bony ridge where the manubrium joins the body of the sternum, called the *sternal angle* or the *angle of Louis*. Directly adjacent to the sternal angle is the 2nd rib and its costal cartilage. From here, using two fingers, “walk down” the interspaces *on an oblique line*, illustrated by the red numbers in Figure 15-2. (Note that the ribs at the lower edge of the sternum may be too close together to count correctly.) To count the intercostal spaces in a woman, displace the breast laterally by having the patient lie supine, or palpate more medially. Avoid pressing too hard on the tender breast tissue.

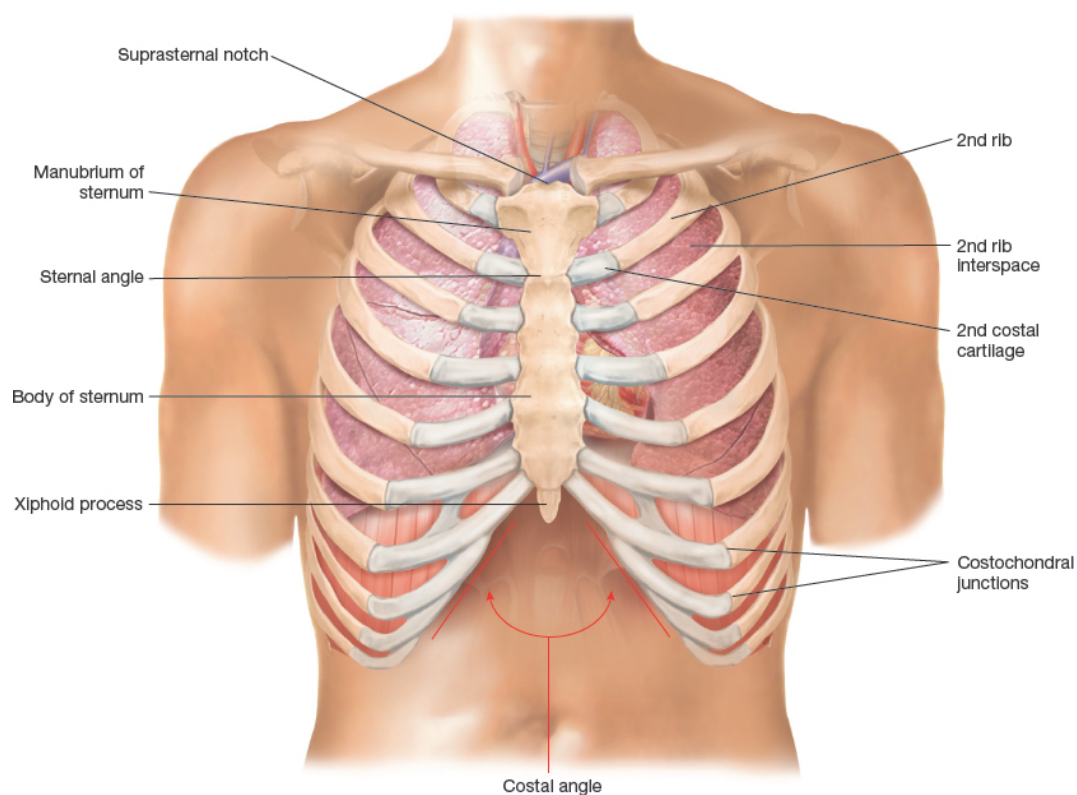

FIGURE 15-1. Chest wall anatomy.

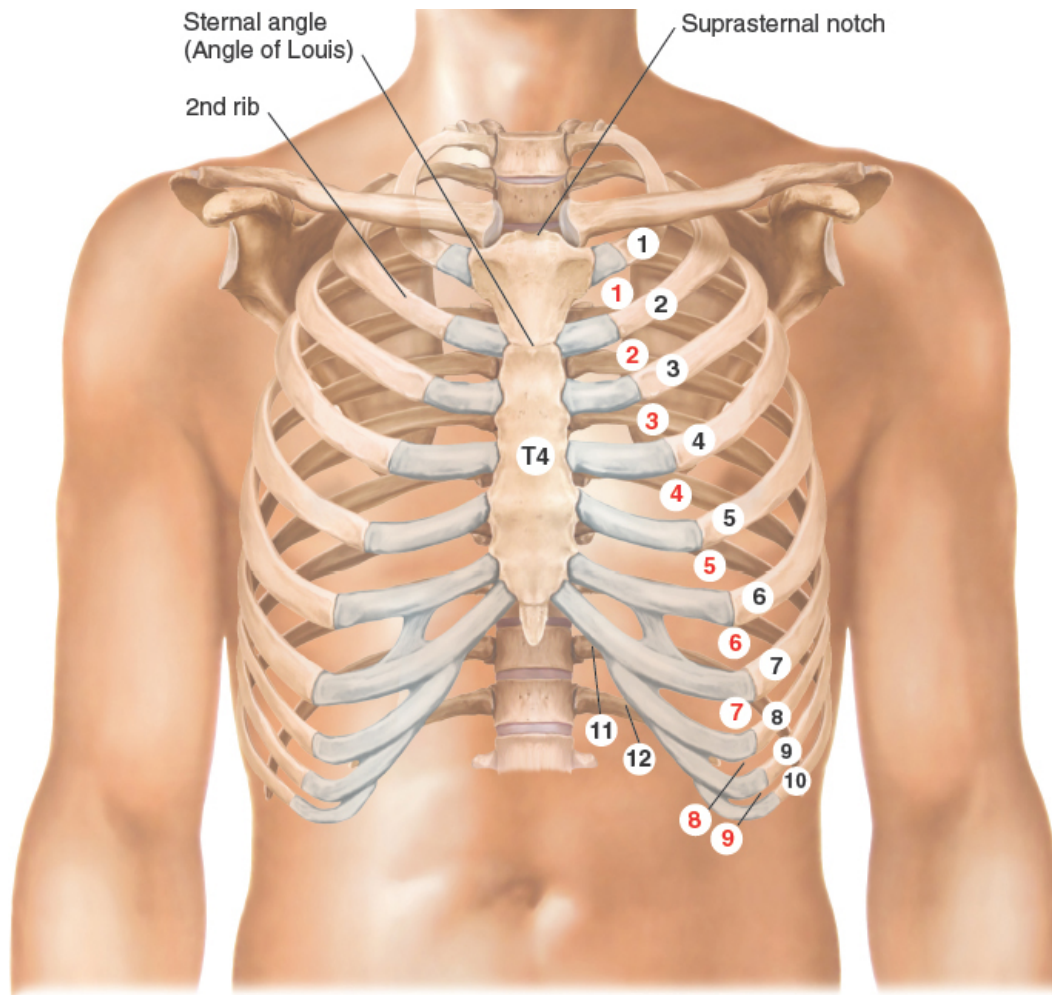

FIGURE 15-2. Anterior ribs (*black*) and intercostal spaces (*red*).

Note special landmarks:

- 2nd intercostal space for needle insertion for decompression of a tension pneumothorax.
- Intercostal space between the 4th and 5th ribs for chest tube insertion.
- Level of the 4th rib for the lower margin of a well-placed endotracheal tube on a chest x-ray.

Neurovascular structures run along the inferior margin of each rib, so needles and tubes should be placed just at the superior rib margins.

Note that the costal cartilages of the first seven ribs articulate with the sternum; the cartilages of the 8th, 9th, and 10th ribs articulate with the costal cartilages just above them. The 11th and 12th ribs, the “floating ribs,” have no anterior attachments. The cartilaginous tip of the 11th rib usually can be felt laterally, and the 12th rib may be felt posteriorly. When palpated, costal cartilages and ribs feel identical.

Posteriorly, the 12th rib is a starting point for counting ribs and intercostal spaces and provides an alternative to the anterior approach (Fig. 15-3). With the fingers of one hand, press in and up against the lower border of the 12th rib; then “walk up” the intercostal spaces, numbered in red in Figure 15-3, or follow a more oblique line up and around to the front of the chest.

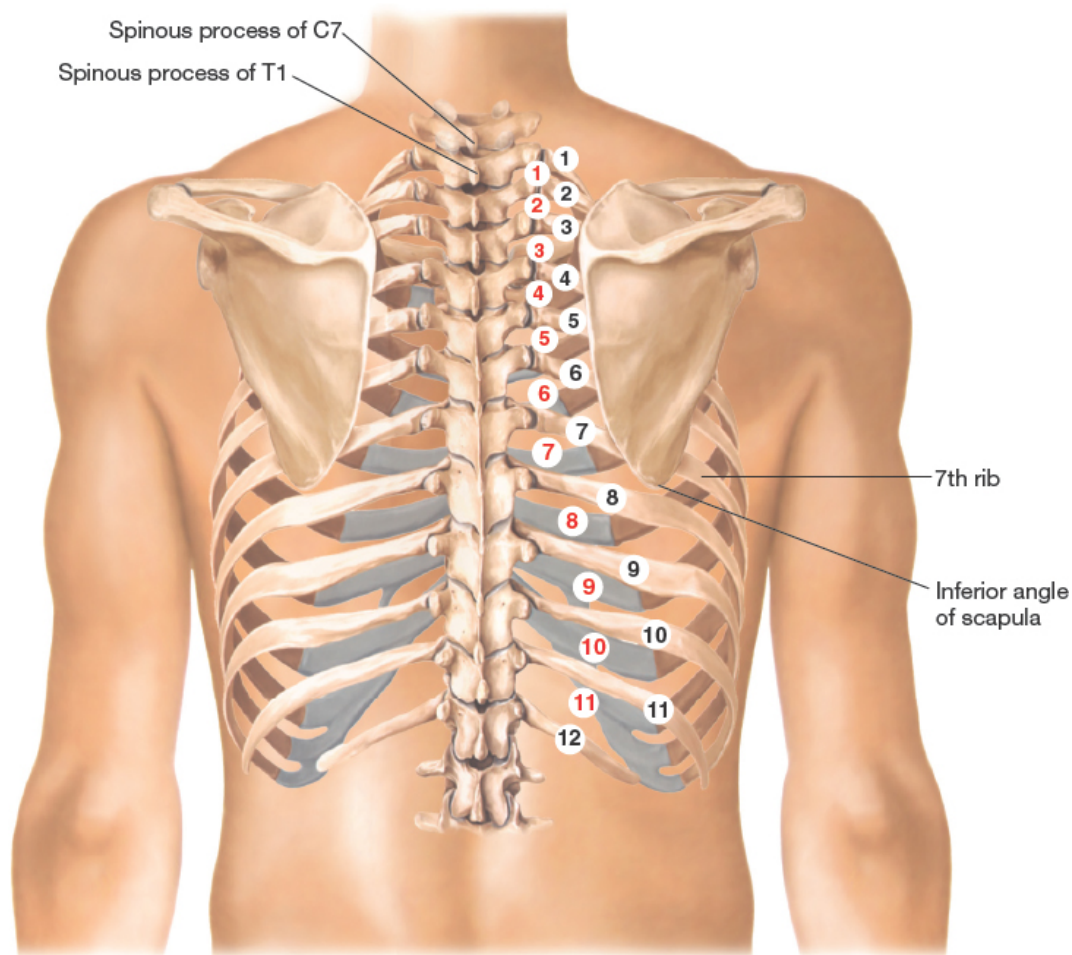

FIGURE 15-3. Posterior ribs (*black*) and intercostal spaces (*red*).

Note the intercostal space between the 7th and 8th ribs as a landmark for thoracentesis with needle insertion immediately superior to the 8th rib.

The inferior tip of the scapula is another useful bony landmark; it usually lies at the level of the 7th rib or intercostal space.

The spinous processes of the vertebrae are also useful landmarks. When the neck is flexed forward, the most protruding process is usually the vertebra of C7. If two processes are equally prominent, they are C7 and T1. You can often palpate and count the processes below them, especially when the spine is flexed.

Chest Circumference.

Visualize a series of vertical lines as shown in Figures 15-4 through 15-6. The midsternal and vertebral lines are easily demarcated and reproducible; the others are visualized.

- *Midsternal line*—drops vertically along the sternum
- *Midclavicular line*—drops vertically from the midpoint of the clavicle
- *Anterior axillary line*—drops vertically from the anterior axillary fold
- *Midaxillary line*—drops vertically from the apex of the axilla
- *Posterior axillary line*—drops vertically from the posterior axillary fold
- *Scapular line*—drops from the inferior angle of the scapula
- *Vertebral line*—overlies the thoracic spinous processes

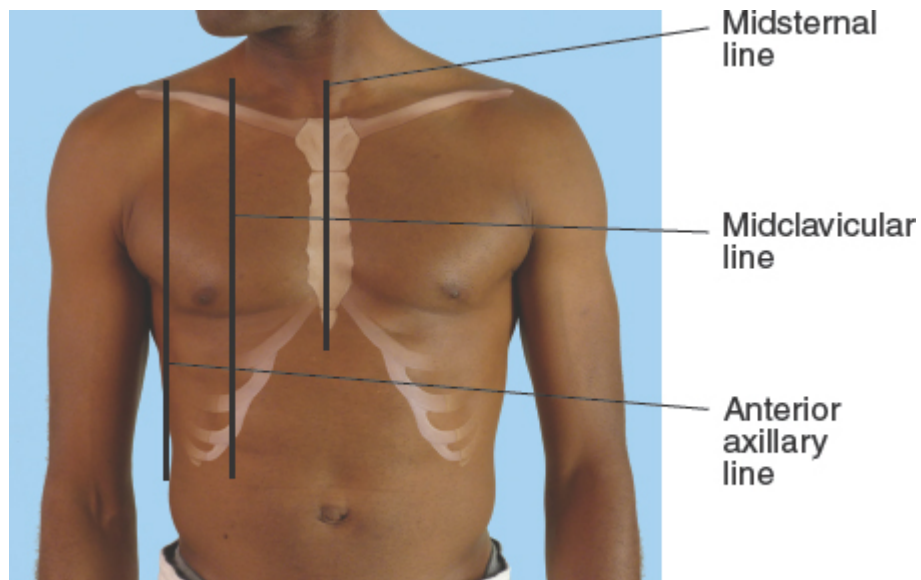

FIGURE 15-4. Midsternal and midclavicular lines.

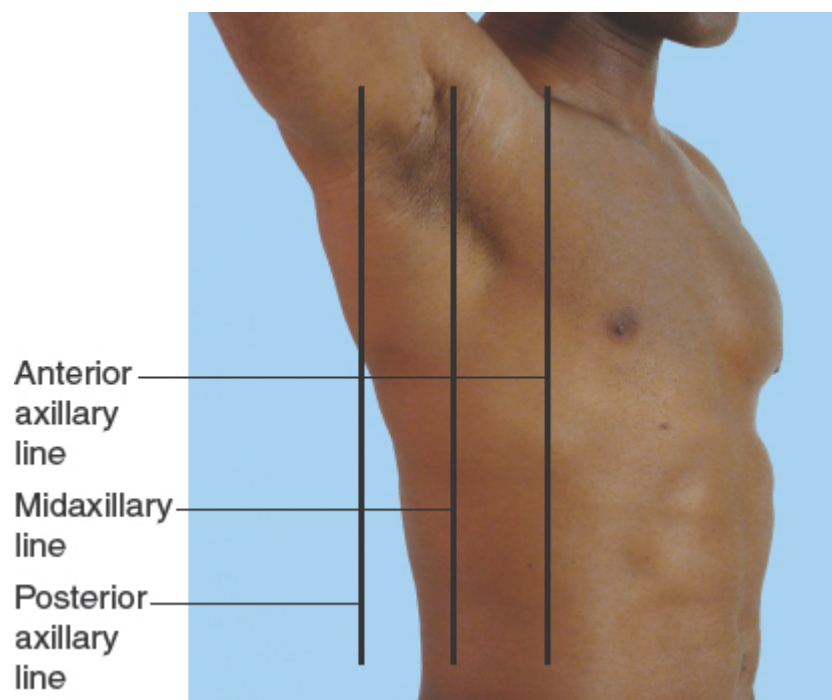

FIGURE 15-5. Anterior axillary, midaxillary, and posterior axillary lines.

The “triangle of safety” is an anatomical region in the midaxillary line formed by the lateral border of the pectoralis major muscle anteriorly, lateral border of the latissimus dorsi posteriorly, and

the nipple line (4th or 5th intercostal space) inferiorly. This triangle represents a “safe position” for chest tube insertion.

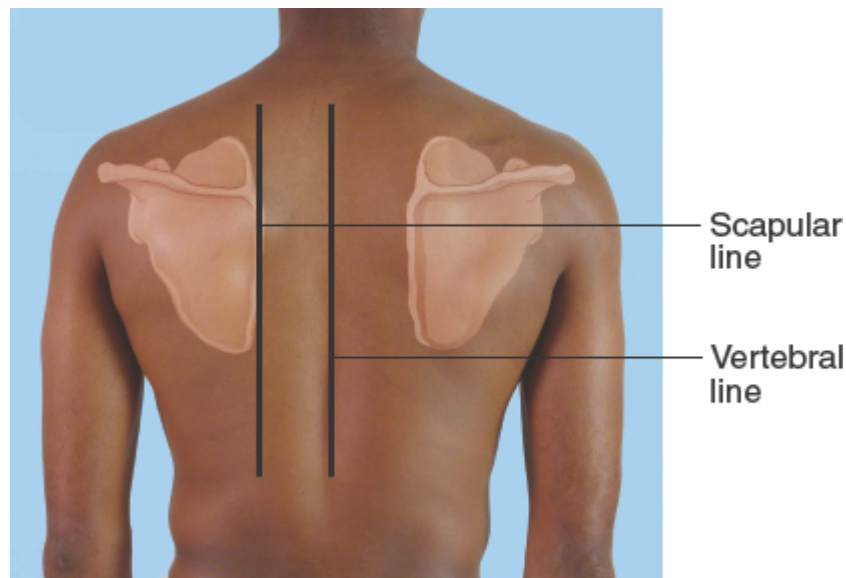

FIGURE 15-6. Vertebral and scapular lines.

Lungs, Fissures, and Lobes.

Picture the lungs and their fissures and lobes on the chest wall. Anteriorly, the apex of each lung rises approximately 2 to 4 cm above the inner third of the clavicle (Fig. 15-7). The lower border of the lung crosses the 6th rib at the midclavicular line and the 8th rib at the midaxillary line. Posteriorly, the lower border of the lung lies at about the level of the T10 spinous process (Fig. 15-8). On inspiration, it descends in the chest cavity during contraction and descent of the diaphragm. Figure 15-9 identifies the right and left lungs on a chest radiograph.

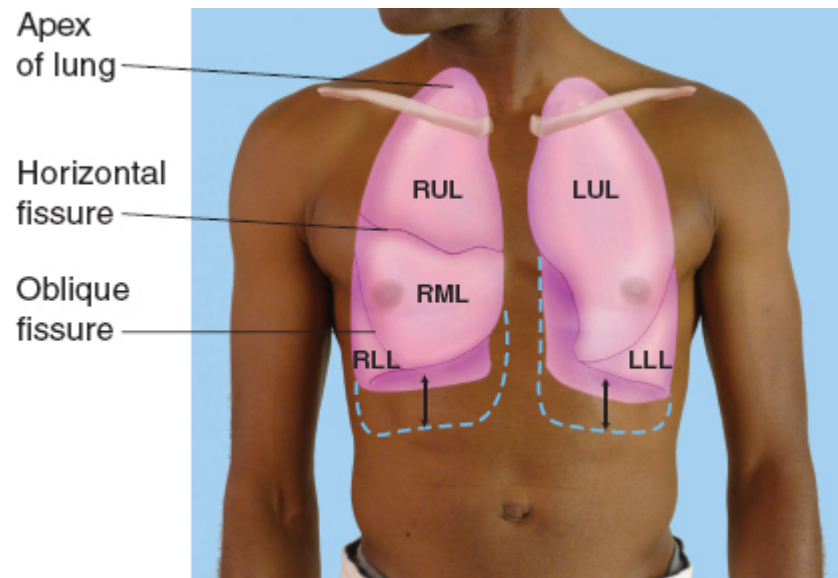

FIGURE 15-7. Anterior view of lung lobes.

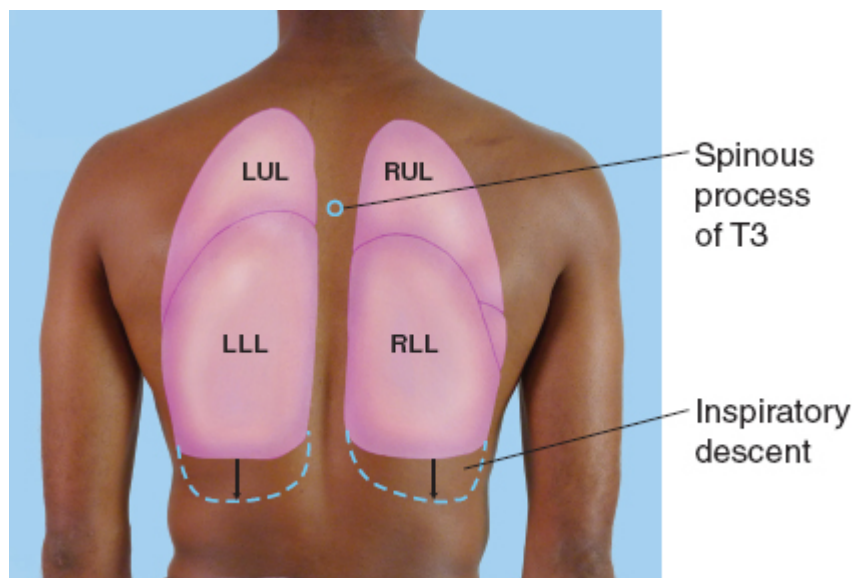

FIGURE 15-8. Posterior view of lung lobes.

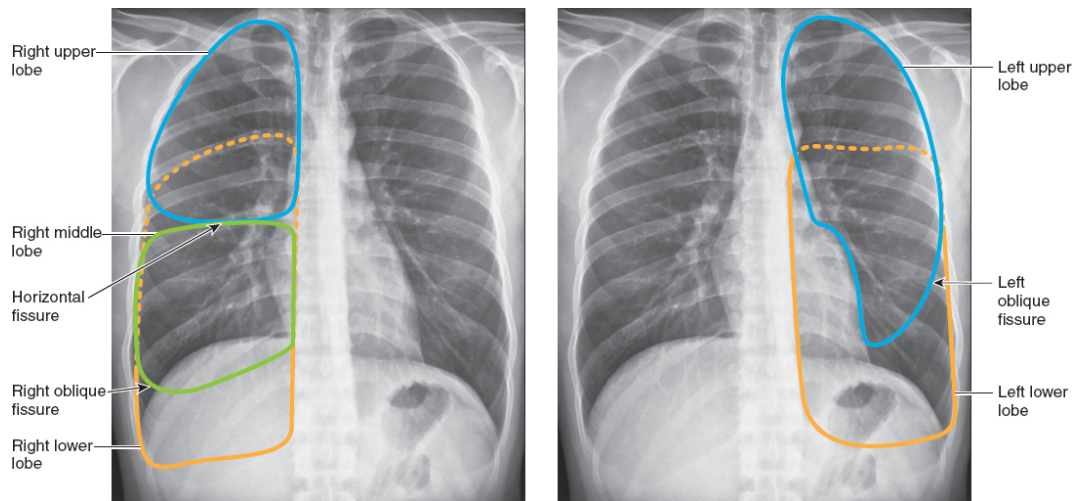

FIGURE 15-9. Right and left lungs in anterior view of a chest radiograph. (From Brant WE, Helms CA. *Brant and Helms Solution: Fundamentals of Diagnostic Radiology*. 3rd ed. Lippincott Williams & Wilkins; 2007, Fig. 1-5.)

Each lung is divided roughly in half by an *oblique (major) fissure*. This fissure may be approximated by a string that runs from the T3 spinous process obliquely down and around the chest to the 6th rib at the midclavicular line (Fig. 15-10). The *right lung* is further divided by the *horizontal (minor) fissure*. Anteriorly, this fissure runs close to the 4th rib and meets the oblique fissure in the midaxillary line near the 5th rib. **The right lung is thus divided into upper, middle, and lower lobes (RUL, RML, and RLL).** The left lung has only two lobes, *upper and lower (LUL, LLL)* as shown in Figure 15-11. Figures 15-12 and 15-13 identify the lobes of the right and left lungs on chest radiographs.

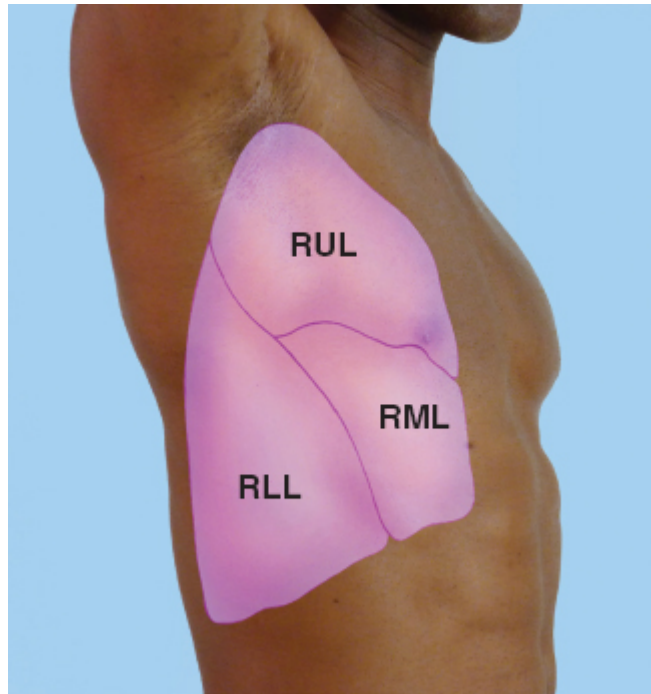

FIGURE 15-10. Right lung lobes and fissures.

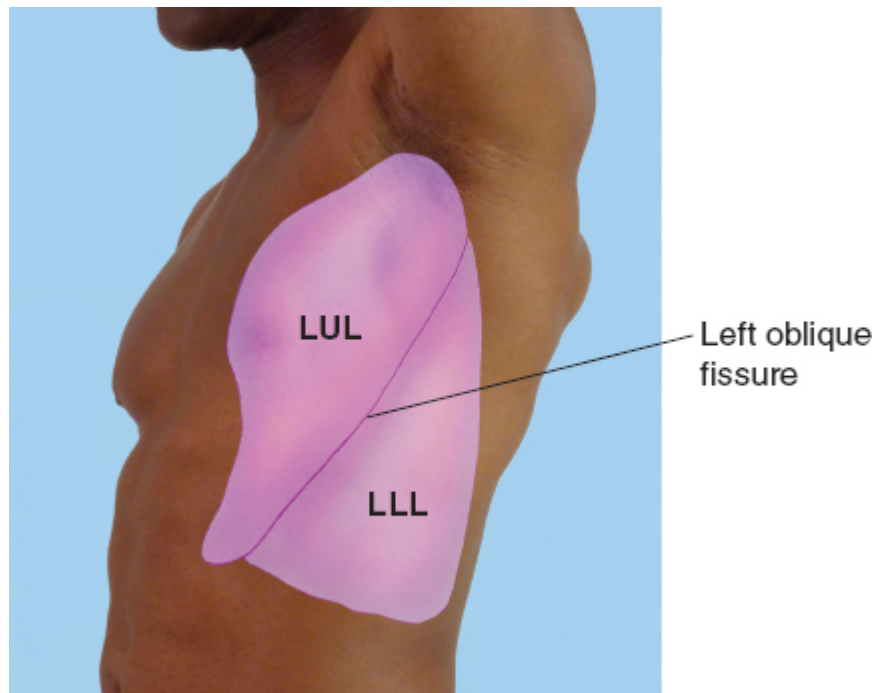

FIGURE 15-11. Left lung lobes and fissures.

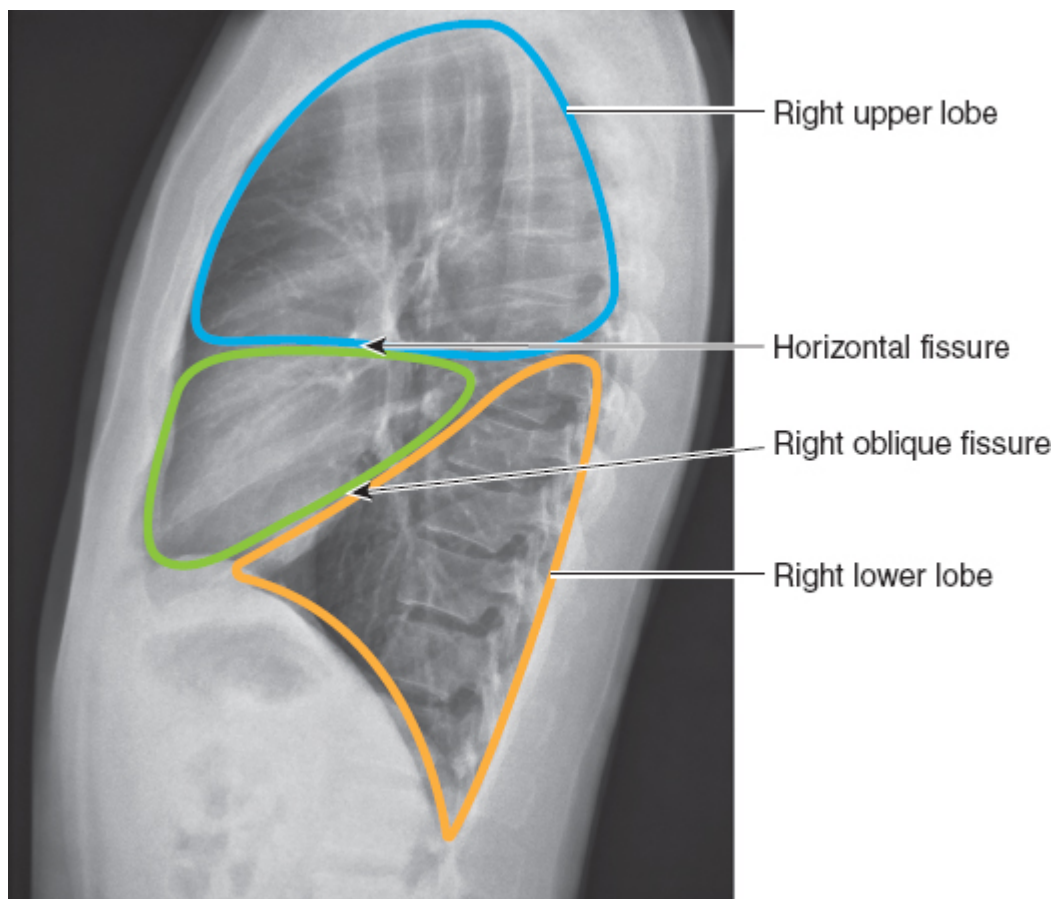

FIGURE 15-12. Lobes of the right lung in lateral view of a chest radiograph. (Modified from Brant WE, Helms CA. *Brant and Helms Solution: Fundamentals of Diagnostic Radiology*. 3rd ed. Lippincott Williams & Wilkins; 2007, [Fig. 21-2](#).)

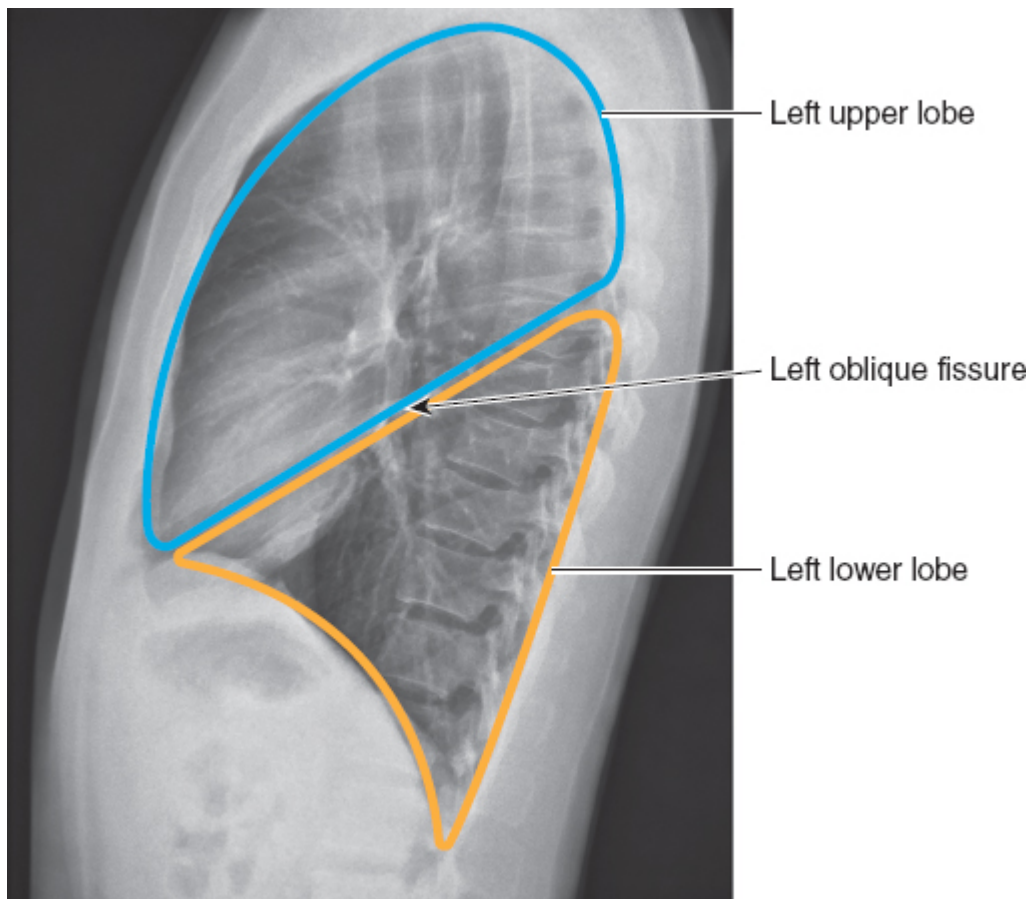

FIGURE 15-13. Lobes of the left lung in lateral view of a chest radiograph. (Modified from Brant WE, Helms CA. *Brant and Helms Solution: Fundamentals of Diagnostic Radiology*. 3rd ed. Lippincott Williams & Wilkins; 2007, [Fig. 21-2](#).)

Learn the general anatomic terms used to locate chest findings as shown in [Box 15-1](#).

Box 15-1. Anatomic Descriptors of the Chest

- *Supraclavicular*—above the clavicles
- *Infraclavicular*—below the clavicles
- *Interscapular*—between the scapulae
- *Infrascapular*—below the scapulae
- *Apices* of the lungs—the uppermost portions
- *Bases* of the lungs—the lowermost portions
- *Upper, middle, and lower lung fields*

Usually, physical examination findings correlate with the underlying lobes. Signs in the right upper lung field, for example, almost certainly originate in

the right upper lobe. However, signs found laterally in the right middle lung field could come from any of the three different lobes.

Trachea and Major Bronchi (Tracheobronchial Tree).

Breath sounds over the trachea and bronchi have a harsher quality than those over the denser lung parenchyma. Learn the locations of these structures. The trachea bifurcates into its mainstem bronchi at the levels of the sternal angle anteriorly and the T4 spinous process posteriorly (Figs. 15-14 and 15-15). The *right main bronchus* is wider, shorter, and more vertical than the left main bronchus and directly enters the hilum of the lung. The *left main bronchus* extends inferolaterally from below the aortic arch and anterior to the esophagus and thoracic aorta and then enters the lung hilum. Each main bronchus then divides into *lobar* then into *segmental bronchi* and *bronchioles*, terminating in the sac-like *alveoli*, where gas exchange occurs.

Aspiration pneumonia is more common in the right middle and lower lobes because the right main bronchus is more vertical. For this same reason, if an endotracheal tube is advanced too far during intubation, it will more likely enter the right mainstem bronchus.

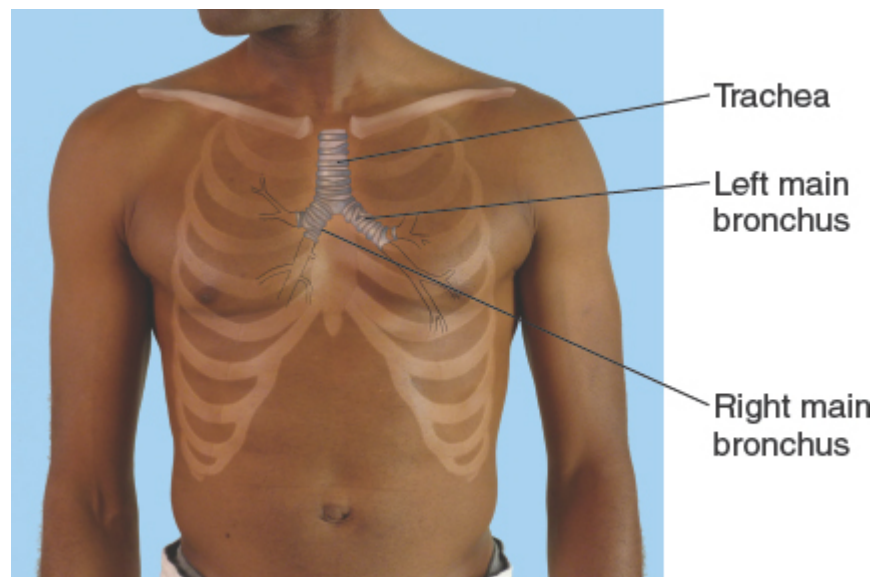

FIGURE 15-14. Trachea and mainstem bronchi, anterior view.

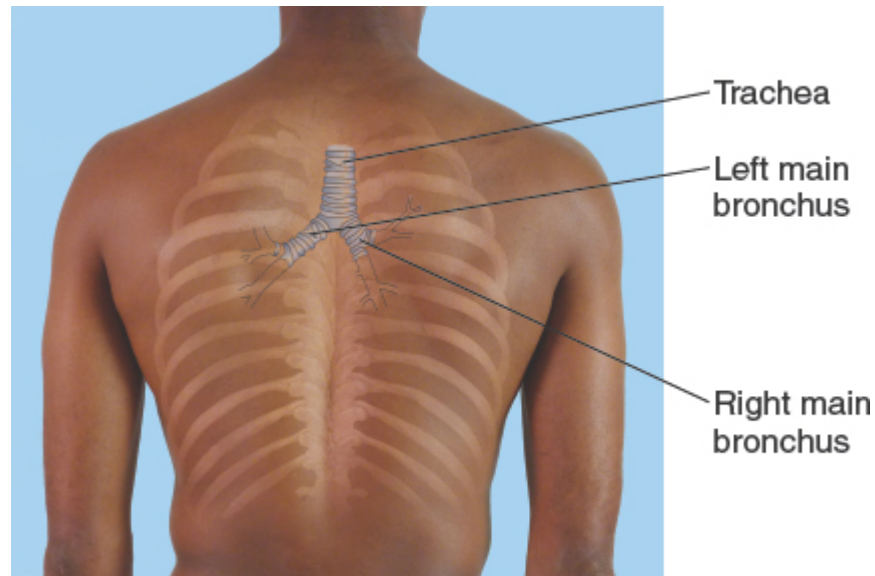

FIGURE 15-15. Trachea and mainstem bronchi, posterior view.

Pleurae.

Two continuous pleural surfaces, or serous membranes, separate the lungs from the chest wall. The *visceral pleura* covers the outer surface of the lungs. The *parietal pleura* lines the pleural cavity along the inner rib cage and the upper surface of the diaphragm. Between the visceral and parietal pleura is the *pleural space*, containing serous pleural fluid. The surface tension of the pleural fluid keeps the lung in contact with the thoracic wall, allowing the lung to expand and contract during respiration. The visceral pleura lacks sensory nerves, but the parietal pleura is richly innervated by the intercostal and phrenic nerves.

Accumulations of pleural fluid, or *pleural effusions*, may be *transudates*, seen in heart failure, cirrhosis, and nephrotic syndrome, or *exudates*, seen in numerous conditions including pneumonia, malignancy, pulmonary embolism, tuberculosis, and pancreatitis.

Irritation of the parietal pleura produces pleuritic pain with deep inspiration in viral pleurisy, pneumonia, pulmonary embolism, pericarditis, and collagen vascular diseases.

Breathing

Breathing is primarily automatic, controlled by respiratory centers in the brainstem that generate the neuronal drive for the muscles of respiration. The principal muscle of inspiration is the *diaphragm*. During inspiration, the diaphragm contracts, descends in the chest, and expands the thoracic cavity, compressing the abdominal contents and pushing out the abdominal wall. The muscles in the rib cage also expand the thorax, especially the *scalenes*, which run from the cervical vertebrae to the first two ribs, and the parasternal intercostal muscles, or *parasternals*, which cross obliquely from the sternum to the ribs. As the thorax expands, intrathoracic pressure decreases, drawing air through the tracheobronchial tree into the alveoli, or distal air sacs, filling the expanding lungs. Oxygen diffuses into the adjacent pulmonary capillaries as carbon dioxide exchanges from the blood into the alveoli.

During expiration, the chest wall and lungs recoil, and the diaphragm relaxes and rises passively. Abdominal muscles assist in expiration. As air flows outward, the chest and abdomen return to their resting positions.

Normal breathing is quiet and easy—barely audible near the open mouth as a faint whish. When a healthy person lies supine, the breathing movements of the thorax are relatively slight. By contrast, the abdominal movements are usually easy to see. In the sitting position, movements of the thorax become more prominent.

During exercise and in certain diseases, extra work is required to breathe, and accessory muscles are recruited; the sternocleidomastoid (SCM) muscles and the scalenes may become visible ([Fig. 15-16](#)).

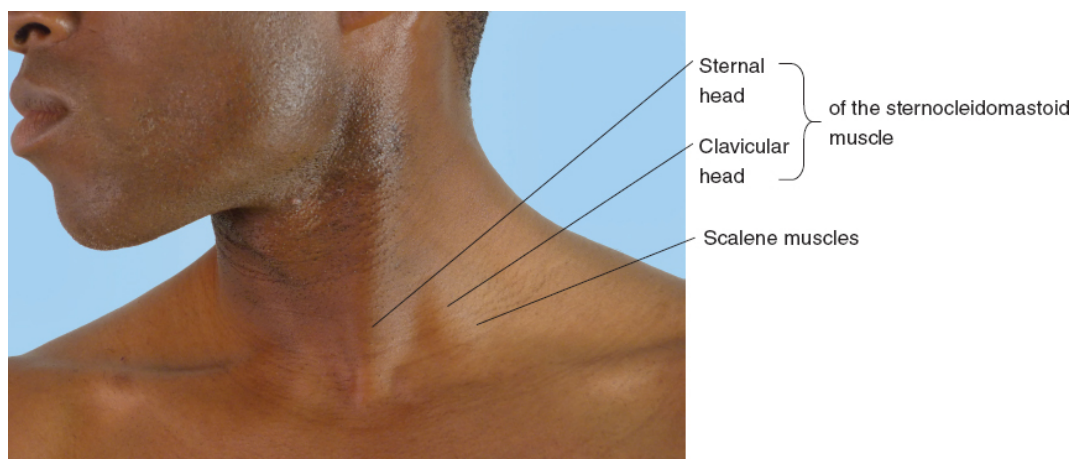

FIGURE 15-16. Accessory muscles in the neck.

HEALTH HISTORY: GENERAL APPROACH

Symptoms arising from disorders of the thorax and lungs are among the most common reasons for patients to see a healthcare provider, and, because these symptoms may result from life-threatening disorders, careful questioning is needed to establish their etiology and significance. Thus, it is important that you begin to learn how to identify signs and symptoms that warrant prompt medical intervention early in the clinical encounter (e.g., inability to speak in full sentences, use of accessory muscles, cyanosis, evidence of low oxygen saturation, and *pulsus paradoxus*). You should obtain a thorough account of the chief complaint or concern, allowing your patients to speak in their own words, with special attention to the effects of position and environmental exposures on their reported symptoms and the impact of these symptoms on their functional capacity. Many common respiratory symptoms may be a manifestation of other systemic disorders, particularly cardiovascular and hematologic diseases, so the examiner should integrate the health history for other systems as indicated by the chief complaint. A thorough past medical history and complete medication and allergy documentation are essential. Finally, because of its relevance and importance in the evaluation of patients with known or suspected pulmonary diseases, the social history should be thoroughly investigated, with special attention to tobacco and recreational drug use, occupational and environmental exposures, and travel history.

Common or Concerning Symptoms

- Shortness of breath (dyspnea) and wheezing
- Cough
- Blood-streaked sputum (hemoptysis)
- Chest pain (see also [Chapter 16: Cardiovascular System](#))
- Daytime sleepiness, snoring and disordered sleep

Shortness of Breath (Dyspnea) and Wheezing

Shortness of breath, or *dyspnea*, is a painless but uncomfortable awareness of breathing that is inappropriate to the level of exertion.¹ Thoroughly assess

this telltale symptom of cardiac and pulmonary disease.

The degree of dyspnea, combined with spirometry, is a key component of important chronic obstructive pulmonary disease (COPD) classification systems that guide patient management.^{2–4}

Ask, “Have you had any difficulty breathing?” Find out if the symptom occurs at rest or with exertion, and how much exertion produces onset. Because of variations in age, body weight, and physical fitness, there is no absolute scale for quantifying shortness of breath. **Instead, make every effort to determine its severity based on the patient’s daily activities.** How many steps or flights of stairs can the patient climb before pausing for breath? What about carrying bags of groceries, vacuuming, and making the bed? Has shortness of breath altered the patient’s lifestyle and daily activities? How? Carefully elicit the timing and setting, any associated symptoms, and relieving or aggravating factors.

See Table 15-1, Dyspnea, pp. 472–475.

Most patients relate shortness of breath to their level of activity. Anxious patients present a different picture. They may describe difficulty taking a deep enough breath, a smothering sensation with inability to get enough air, and *paresthesias*, which are sensations of tingling or “pins and needles” around the lips or in the extremities.

Anxious patients may have episodic dyspnea during both rest and exercise and also hyperventilation, or rapid shallow breathing.

Wheezes are musical respiratory sounds that may be audible to the patient and to others.

Wheezing occurs in partial lower airway obstruction from secretions and tissue inflammation in asthma, or from a foreign body.⁵

Cough

Cough is a common symptom that ranges in significance from trivial to ominous. Typically, cough is a reflex response to stimuli that irritate

receptors in the larynx, trachea, or large bronchi. These stimuli include mucus, pus, and blood as well as external agents such as allergens, dust, foreign bodies, and even extremely hot or cold air. Other causes include inflammation of the respiratory mucosa, pneumonia, pulmonary edema, and compression of the bronchi or bronchioles from a tumor or enlarged peribronchial lymph nodes. Cough may also be cardiovascular in origin.

See Table 15-2, Cough and Hemoptysis.

Cough can signal left-sided heart failure.

For complaints of cough, pursue a thorough assessment. Establish the duration. Is the cough *acute*, lasting less than 3 weeks; *subacute*, lasting 3 to 8 weeks; or *chronic*, more than 8 weeks?

The most common cause of acute cough is viral upper respiratory infections. Also consider acute bronchitis, pneumonia, left-sided heart failure, asthma, foreign body, smoking, and ACE-inhibitor therapy. Postinfectious cough, pertussis, acid reflux, bacterial sinusitis, and asthma can cause subacute cough. Chronic cough is seen in postnasal drip, asthma, gastroesophageal reflux, chronic bronchitis, and bronchiectasis.⁶⁻¹³

Ask whether the cough is *dry* or *productive* of sputum, or phlegm.

Mucoid sputum is translucent, white, or gray and seen in viral infections and cystic fibrosis; purulent sputum—yellow or green—often accompanies bacterial pneumonia.

Ask the patient to describe the *volume* of any sputum and its *color*, *odor*, and *consistency*.

Foul-smelling sputum is present in anaerobic lung abscess, thick tenacious sputum in cystic fibrosis.

To help patients quantify volume, try a multiple-choice question. “How much do you think you cough up in 24 hours: a teaspoon, tablespoon, quarter cup, half cup, cupful?” If possible, ask the patient to cough into a tissue; inspect the phlegm, and note its characteristics. The symptoms associated with a cough often lead to its cause.

Large volumes of purulent sputum are present in bronchiectasis and lung abscess.

Diagnostically helpful symptoms include fever and productive cough in pneumonia; wheezing in asthma; and chest pain, dyspnea, and orthopnea in acute coronary syndromes.

Hemoptysis

Hemoptysis refers to blood coughed up from the lower respiratory tract; it may vary from blood-streaked sputum to frank blood. For patients reporting hemoptysis, quantify the volume of blood produced, the setting and activity, and any associated symptoms. Hemoptysis is rare in infants, children, and adolescents.

See Table 15-2, Cough and Hemoptysis, pp. 476–477. Causes include bronchitis; malignancy; cystic fibrosis; and, less commonly, bronchiectasis, mitral stenosis, Goodpasture syndrome, and granulomatosis with polyangiitis (formerly Wegener granulomatosis). *Massive hemoptysis* (>500 mL over a 24-hour period or ≥ 100 mL/hr) may be life-threatening.¹⁴

Before using the term “hemoptysis,” try to confirm the source of the bleeding. Blood or blood-streaked material may originate in the nose, mouth, pharynx, or gastrointestinal (GI) tract and is easily mislabeled. If vomited, it probably originates in the GI tract. Occasionally, however, blood from the nasopharynx or the GI tract is aspirated and then coughed out.

Blood originating in the stomach is usually darker than blood from the respiratory tract and may be mixed with food particles.

Chest Pain

Complaints of chest pain or chest discomfort raise concerns about the heart but often arise from other structures in the thorax and lungs. To assess this symptom, you must pursue a dual investigation of both thoracic and cardiac causes. Sources of chest pain are listed in Box 15-2. For this important symptom, keep all of these possibilities in mind.

See Table 15-3, Chest Pain, pp. 478–479.

Box 15-2. Sources of Chest Pain and Related Causes

Source	Possible Causes
Myocardium	Angina pectoris, myocardial infarction, myocarditis
Pericardium	Pericarditis
Aorta	Aortic dissection
Trachea and large bronchi	Bronchitis
Parietal pleura	Pericarditis, pneumonia, pneumothorax, pleural effusion, pulmonary embolus, connective tissue disease
Chest wall, including the skin, musculoskeletal and neurologic systems	Costochondritis, herpes zoster
Esophagus	Gastroesophageal reflux disease, esophageal spasm, esophageal tear
Extrathoracic structures such as the neck, gallbladder, and stomach	Cervical arthritis, biliary colic, gastritis

Chest pain is reported in one in four patients with panic and anxiety disorders.^{15–17}

This section focuses on *pulmonary complaints*. For symptoms of exertional chest pain, palpitations, shortness of breath when supine (*orthopnea*) or at night relieved by sitting upright (*paroxysmal nocturnal dyspnea*), and edema, see Chapter 16, Cardiovascular System (see p. 504).

Always start your interview with an open-ended question. “Do you have any discomfort or unpleasant feelings in your chest?” Ask the patient to point to the location of the pain in the chest. Watch for any gestures as the patient describes the pain. Elicit all seven attributes of chest pain to distinguish among its various causes (see p. 502).

A clenched fist over the sternum (*Levine sign*) suggests angina pectoris; a finger pointing to a tender spot on the chest wall

suggests musculoskeletal pain; a hand moving from the neck to the epigastrium may suggest heartburn.

Lung tissue has no pain fibers. The pericardium also has few pain fibers.

Pain in conditions such as pneumonia and pulmonary infarction usually arises from inflammation of the adjacent parietal pleura. Muscle strain from prolonged recurrent coughing or costochondral inflammation may also be responsible. The pain of pericarditis stems from inflammation of the adjacent parietal pleura.

Extrapulmonary sources of chest pain include gastroesophageal reflux disease and anxiety, but the mechanism remains obscure.¹⁸

Daytime Sleepiness, Snoring and Disordered Sleep

Patients may report excessive daytime sleepiness and fatigue. Ask about problems with snoring, witnessed *apneas* (defined as breathing cessation for ≥ 10 seconds), awakening with a choking sensation, or morning headache.

These symptoms, especially daytime sleepiness and snoring, are hallmarks of obstructive sleep apnea (OSA), commonly seen in patients with obesity, posterior malocclusion of the jaw (*retrognathia*), treatment-resistant hypertension, heart failure, atrial fibrillation, stroke, and type 2 diabetes. Mechanisms include instability of the brainstem respiratory center, disordered sleep arousal, disordered contraction of upper airway muscles (*genioglossus malfunction*), and anatomic changes contributing to airway collapse such as obesity, among others.^{19,20}

PHYSICAL EXAMINATION: GENERAL APPROACH

The physical examination of the thorax and lungs employs the four classic techniques of inspection, palpation, percussion, and auscultation discussed in this chapter; however, the physical examination of the respiratory system

should begin during the interview of the patient. You can elicit a large amount of information just from observing the patient speak. The inability to speak in full sentences before stopping to take a breath suggests increased respiratory drive or impairment of ventilation with reduced vital capacity. Likewise, evidence of increased work of breathing (supraclavicular retractions, use of accessory muscles of ventilation, and the *tripod position*, characterized by sitting with hands braced on the knees) is indicative of increased airways resistance or stiff lungs and/or chest wall.

When measuring vital signs, you should accurately assess the respiratory rate by carefully observing the rate of rise of the chest wall. In addition, you should ask patients with exertional dyspnea to walk under observation in order to reproduce the symptoms while closely monitoring their oximetry to note any desaturation at rest or with activity. During the general examination, look for signs of hypoxemia (cyanosis), anemia (pale conjunctivae), and extrapulmonary manifestations of lung disease (clubbing). Examination of the chest should focus on symmetry of movement; percussion (dullness indicative of pleural effusion or atelectasis, hyperresonance a sign of emphysema); and auscultation (wheezes, crackles, rhonchi, prolonged expiratory phase, and/or diminished breath are clues to disorders of the airways or lung parenchyma). A careful cardiac examination is necessary to identify signs of elevated right-sided heart pressures (jugular venous distention, peripheral edema, accentuated pulmonic component of the second heart sound), left ventricular dysfunction (S_3 and S_4 gallops), and valvular disease (murmurs). Finally, it is also important to examine the abdomen with the patient in the supine position to identify whether there is paradoxical movement of the abdomen (inward motion during inspiration), a sign of diaphragmatic weakness. For best results, examine the posterior thorax and lungs while the patient is sitting, and the anterior thorax and lungs with the patient supine. Be considerate when draping the patient, allowing for maximal exposure of the area to be examined yet mindful of the patient's sense of comfort with the examination.

TECHNIQUES OF EXAMINATION

Key Components of the Thorax and Lung Examination

- Survey respiration (rate, rhythm, depth, effort of breathing, signs of respiratory distress).
- Examine the anterior and posterior chest:
- Inspect the chest (deformities, muscle retraction, lag).
- Palpate the chest (tenderness, bruising, sinus tracts, respiratory expansion, fremitus).
- Percuss the chest (flat, dull, resonant, hyperresonant or tympanitic).
- Auscultate the chest (breath sounds, adventitious, transmitted voice sounds).

Initial Survey of Respiration and the Thorax

Even though the respiratory rate might already be recorded, again carefully observe the *rate, rhythm, depth, and effort of breathing*. A healthy resting adult breathes quietly and regularly about 20 times a minute. Note whether expiration lasts longer than usual.

See Table 15-4, Abnormalities in Rate and Rhythm of Breathing, p. 480, including bradypnea, tachypnea, hyperventilation, Cheyne–Stokes breathing, and ataxic breathing. Delayed expiration occurs in COPD.

Signs of Respiratory Distress.

Begin by observing the patient for signs of respiratory distress.

- Assess the respiratory rate for *tachypnea* (>25 breaths/min).
- Inspect the patient's color for *cyanosis* or *pallor*. Recall earlier relevant findings, such as the shape and color of the fingernails.

Cyanosis in the lips, tongue, and oral mucosa signals hypoxia. Pallor and sweating (*diaphoresis*) are common in acute coronary syndromes and heart failure. Clubbing of the nails (see p. 325) occurs in bronchiectasis, congenital heart disease, pulmonary fibrosis, cystic fibrosis, lung abscess, and malignancy.

- Listen for *audible sounds of breathing*. Is there audible whistling during inspiration over the neck or lungs?

Audible high-pitched inspiratory whistling, or **stridor**, is an ominous sign of upper airway obstruction in the larynx or trachea that requires urgent airway evaluation.

- Inspect the neck. During inspiration, is there contraction of the accessory muscles, namely the SCM and scalene muscles, or supraclavicular retraction? During expiration, is there contraction of the intercostal or abdominal oblique muscles? Is the trachea midline?

Accessory muscle use can signal increased ventilatory requirements due to airways and/or parenchymal lung disease or respiratory muscle fatigue. Lateral displacement of the trachea occurs in pneumothorax, pleural effusion, and atelectasis.

- Also observe the shape of the chest, which is normally wider than it is deep. The ratio of the anteroposterior (AP) diameter to the lateral chest diameter is usually 0.7 to 0.75 up to 0.9 and increases with aging.²¹

The AP ratio may exceed 0.9 in COPD, producing a barrel-chest appearance, although evidence of this correlation is conflicting.

Posterior Chest

With the patient sitting, examine the posterior thorax and lungs. The patient's arms should be folded across the chest with hands resting, if possible, on the opposite shoulders. This position swings the scapulae laterally and increases access to the lung fields. Then ask the patient to lie down.

For patients who cannot sit up, ask for assistance so that you can examine the posterior chest in the sitting position. If this is not possible, roll the patient to one side and then to the other. Percuss and auscultate both lungs in each position. Because ventilation is relatively greater in the dependent lung, you are more likely to hear abnormal wheezes or crackles on the dependent side (see p. 460).

Inspection.

Standing in a midline position behind the patient, try to visualize the underlying lobes and compare the right lung field with the left, carefully

noting any asymmetries. Note the shape of the chest such as a **barrel chest** or and how the chest moves, including the following:

See Table 15-5, Deformities of the Thorax, p. 481.

- Deformities or asymmetry in chest expansion

Asymmetric expansion occurs in large pleural effusions.

- Abnormal muscle retraction of the intercostal spaces during inspiration, most visible in the lower intercostal spaces

Retraction occurs in severe asthma, COPD, or upper airway obstruction.

- Impaired respiratory movement on one or both sides or a unilateral *lag* (or delay) in movement

Unilateral impairment or *lagging* suggests pleural disease from asbestosis or silicosis; it is also seen in phrenic nerve damage or trauma.

Palpation.

As you palpate the chest, focus on areas of tenderness or bruising, respiratory expansion, and fremitus.

Intercostal tenderness can develop over inflamed pleurae, costal cartilage tenderness in costochondritis.

- Identify tender areas. Carefully palpate any area where the patient reports pain or has visible lesions or bruises. Note any palpable *crepitus*, defined as a crackling or grinding sound over bones, joints, or skin, with or without pain, due to air in the subcutaneous tissue.

Tenderness, bruising, and bony “step-offs” are common over a fractured rib. Crepitus may be palpable in overt fractures and arthritic joints; crepitus and chest wall edema are seen in mediastinitis.

- Assess any skin abnormalities such as masses or *sinus tracts* (blind, inflammatory, tube-like structures opening onto the skin).

Although rare, sinus tracts suggest infection of the underlying pleura and lung (as in tuberculosis or actinomycosis).

- Test *chest expansion*. Place your thumbs at about the level of the 10th ribs, with your fingers loosely grasping and parallel to the lateral rib cage (Fig. 15-17). As you position your hands, slide them medially just enough to raise a loose fold of skin between your thumbs over the spine. Ask the patient to inhale deeply. Watch the distance between your thumbs as they move apart during inspiration and feel for the range and symmetry of the rib cage as it expands and contracts. This movement is sometimes called *lung excursion*.



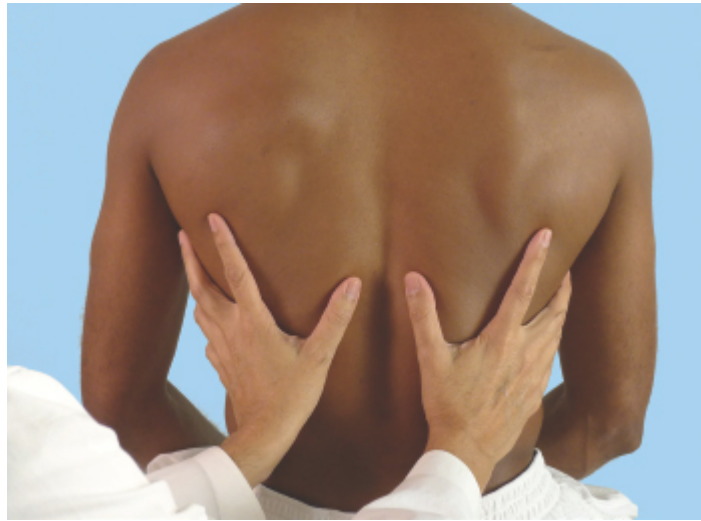

FIGURE 15-17. Assessing chest expansion.

Unilateral decrease or delay in chest expansion occurs in chronic fibrosis of the underlying lung or pleura, pleural effusion, lobar pneumonia, pleural pain with associated splinting, unilateral bronchial obstruction, and paralysis of the hemidiaphragm.

- Palpate both lungs for symmetric *tactile fremitus* (Fig. 15-18). *Fremitus* refers to the palpable vibrations that are transmitted through the bronchopulmonary tree to the chest wall as the patient is speaking and is normally symmetric. Fremitus is typically more prominent in the interscapular area than in the lower lung fields and easier to detect over the right lung than the left. It disappears below the diaphragm.

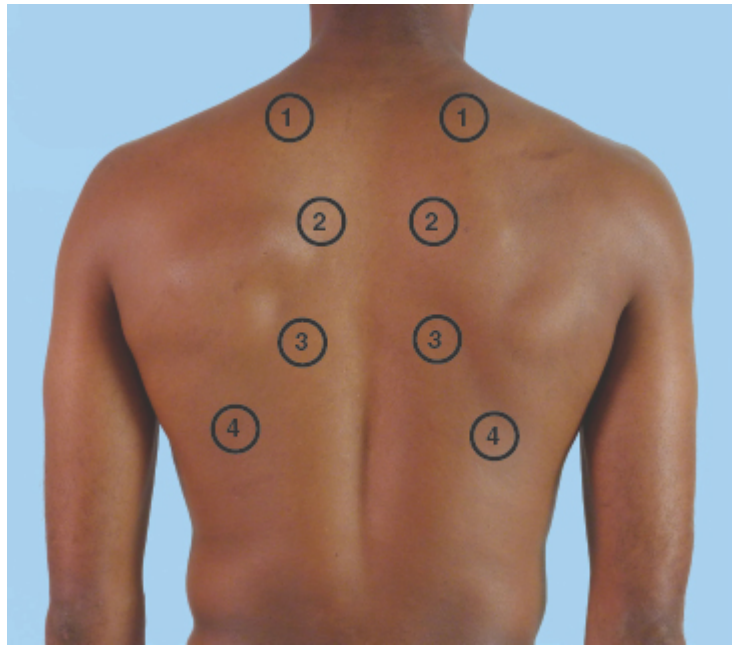

FIGURE 15-18. Locations for palpating fremitus.

Tactile fremitus is decreased or absent when the voice is higher pitched or soft or when the transmission of vibrations from the larynx to the surface of the chest is impeded by a thick chest wall, an obstructed bronchus, COPD, pleural effusion, fibrosis, air (*pneumothorax*), or an infiltrating tumor.

To detect fremitus, use either the ball (the bony part of the palm at the base of the fingers) or the ulnar surface of your hand to optimize the vibratory sensitivity of the bones in your hand. Ask the patient to repeat the words “*ninety-nine*” or “*one-one-one*.” Initially practice with one hand until you feel the transmitted vibrations. Use both hands to palpate and *compare symmetric areas of the lungs* in the pattern shown in [Figure 15-18](#). Identify and locate any areas of *increased*, *decreased*, or *absent* fremitus. If fremitus is faint, ask the patient to speak more loudly or in a deeper voice.

Asymmetric decreased fremitus raises the likelihood of unilateral pleural effusion, pneumothorax, or neoplasm, which decreases transmission of low-frequency sounds; asymmetric increased fremitus occurs in unilateral pneumonia which increases transmission through consolidated tissue.²²

Tactile fremitus is a somewhat imprecise assessment technique but does direct your attention to possible asymmetries. Confirm any disparities by listening for underlying breath sounds, voice sounds, and whispered voice sounds. All these attributes should increase or decrease together.

Percussion.

Percussion is one of the most important techniques of physical examination of the chest. Percussion sets the chest wall and underlying tissues in motion, producing audible sound and palpable vibrations. Percussion helps you establish whether the underlying tissues are air-filled, fluid-filled, or consolidated. The percussion blow penetrates only 5 to 7 cm into the chest, however, and will not aid in detection of deep-seated lesions. The technique of percussion can be practiced on any surface. As you practice, listen for changes in percussion notes over different types of materials or different parts of the body. The key points for good technique, described for a right-handed person, are detailed below:

- Hyperextend the middle finger of your left hand, known as the *pleximeter finger*. Press its distal interphalangeal joint firmly on the lung surface to be percussed (Fig. 15-19). Avoid surface contact by any other part of the hand because this dampens out vibrations. Note that the thumb and second, fourth, and fifth fingers are not touching the chest wall.



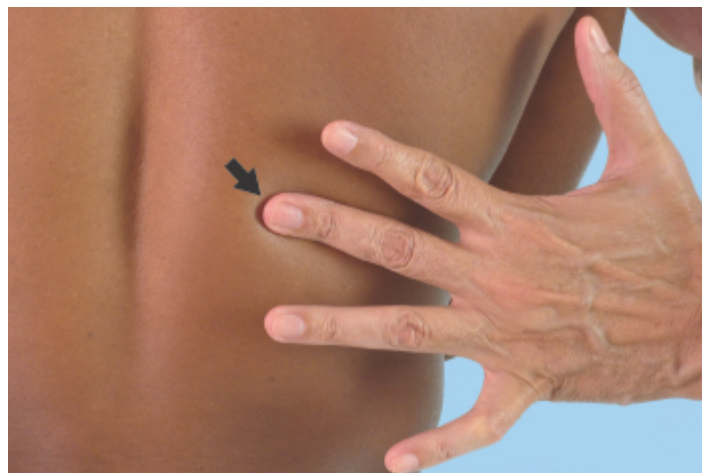

FIGURE 15-19. The pleximeter finger is placed firmly on the chest wall.

- Position your right forearm quite close to the surface, with the hand cocked upward. The middle finger should be partially flexed, relaxed, and poised

to strike.

- With a quick, sharp but relaxed wrist motion, strike the pleximeter finger with the right middle finger, called the *plexor finger* (Fig. 15-20). Aim at your distal interphalangeal joint. Your goal is to transmit vibrations through the bones of this joint to the underlying chest wall. Use the same force for each percussion strike and the same pleximeter pressure to avoid changes in the percussion note due to your technique rather than underlying findings.



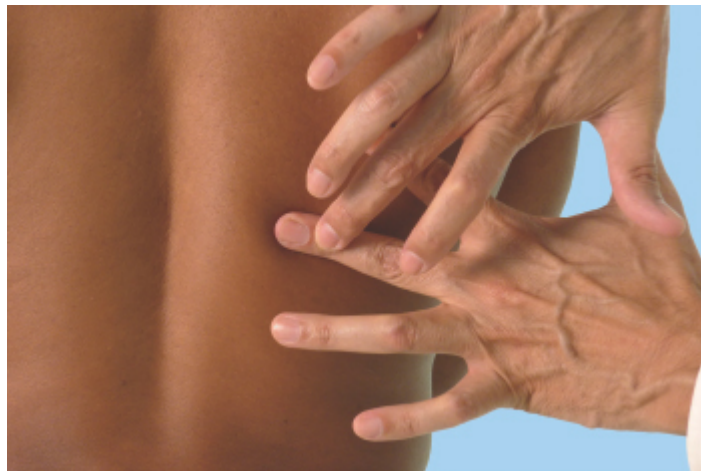

FIGURE 15-20. Striking the pleximeter finger with the right middle finger.

- Strike using the tip of the plexor finger, not the finger pad. The striking finger should be almost at right angles to the pleximeter. A short fingernail is recommended to avoid injuring your knuckle.
- Withdraw your striking finger quickly to avoid damping the vibrations you have created (Fig. 15-21).



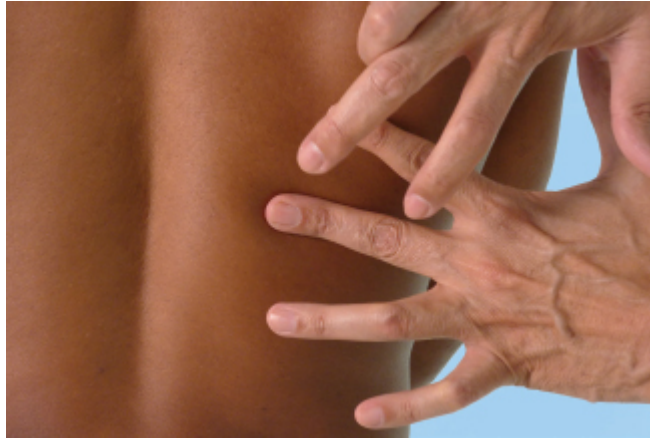

FIGURE 15-21. Withdraw the striking finger quickly.

In summary, the movement is at the wrist. It is directed, brisk, yet relaxed and slightly bouncy.

Percussion Notes. With your plexor or striking finger, use the lightest percussion that produces a clear note. A thick chest wall requires a more forceful percussion blow than a thin one. **However, if a louder note is needed, apply more pressure with the pleximeter finger.**

When percussing the lower posterior chest, stand somewhat to the side rather than directly behind the patient. In this position it is easier to place your pleximeter finger more firmly on the chest, making your plexor strike more effective by creating a better percussion note.

- When comparing two areas, use the same percussion technique in both areas. Percuss or strike twice in each location and listen for differences in the percussion notes at the two locations.
- Learn to identify five percussion notes—*flat*, *dull*, *resonant*, *hyperresonant*, and *tympanitic* (**Box 15-3**). You can practice four of them on yourself. These notes differ in their basic qualities of sound, intensity, pitch, and duration. Train your ear by concentrating on one quality at a time as you percuss first in one location, then in another. Review the description of percussion notes on p. 458. **Healthy lungs are resonant.**

Box 15-3. Percussion Notes and Their Characteristics

	Relative Intensity	Relative Pitch	Relative Duration	Example of Location	Pathologic Examples
Flat	Soft	High	Short	Thigh	Large pleural effusion
Dull	Medium	Medium	Medium	Liver	Lobar pneumonia
Resonant	Loud	Low	Long	Healthy lung	Simple chronic bronchitis
Hyperresonant	Very loud	Lower	Longer	Usually none	COPD, pneumothorax
Tympanitic	Loud	High ^a	Longer	Gastric air bubble or puffed-out cheek	Large pneumothorax

^aDistinguished mainly by its musical timbre.

While the patient keeps both arms crossed in front of the chest, percuss the thorax in symmetric locations on each side from the apex to the base.

Dullness replaces *resonance* when fluid or solid tissue replaces air-containing lung or occupies the pleural space beneath your percussing fingers. Examples include: lobar pneumonia, in which the alveoli are filled with fluid and blood cells, and pleural accumulations of serous fluid (pleural effusion), blood (*hemothorax*), pus (*empyema*), fibrous tissue, or tumor. Dullness makes pneumonia and pleural effusion three to four times more likely, respectively.²³

- Percuss one side of the chest and then the other at each level in a *ladder-like pattern*, as shown in [Figure 15-22](#). Omit the areas over the scapulae—the thickness of muscle and bone alters the percussion notes over the lungs. Identify and locate the area and quality of any abnormal percussion note.

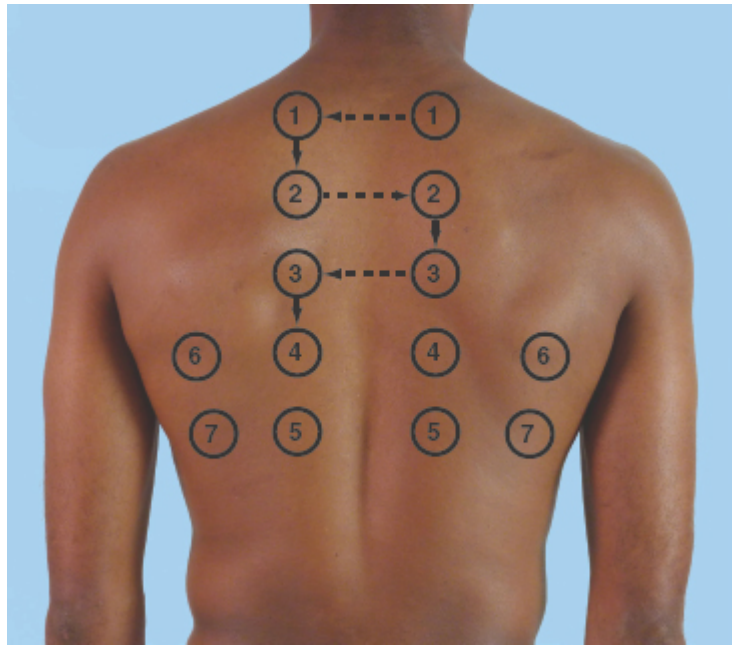

FIGURE 15-22. “Ladder” pattern for percussion and auscultation.

Generalized hyperresonance is common over the hyperinflated lungs of COPD or asthma. Unilateral hyperresonance suggests a large pneumothorax or an air-filled bulla.

- Identify the descent of the diaphragm, or *diaphragmatic excursion*. First, determine the level of diaphragmatic dullness during quiet respiration. Holding the pleximeter finger above and parallel to the expected level of dullness, percuss downward in progressive steps until dullness clearly replaces resonance. Confirm this level of change by percussing downward from adjacent areas both medially and laterally (Fig. 15-23).

This technique tends to overestimate actual movements of the diaphragm.²⁴

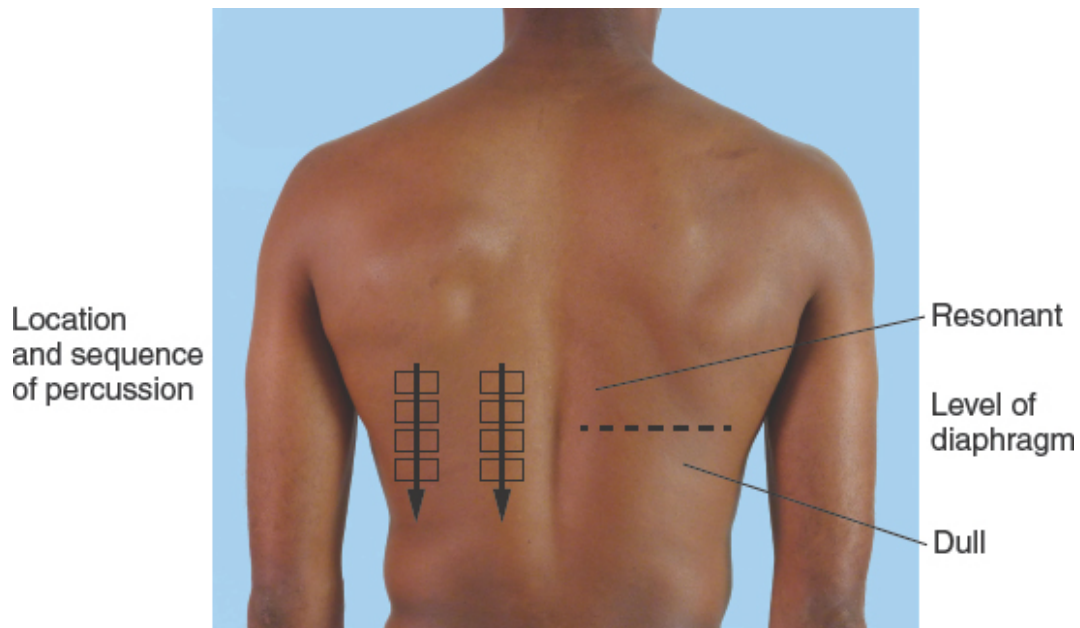

FIGURE 15-23. Identifying the extent of diaphragmatic excursion.

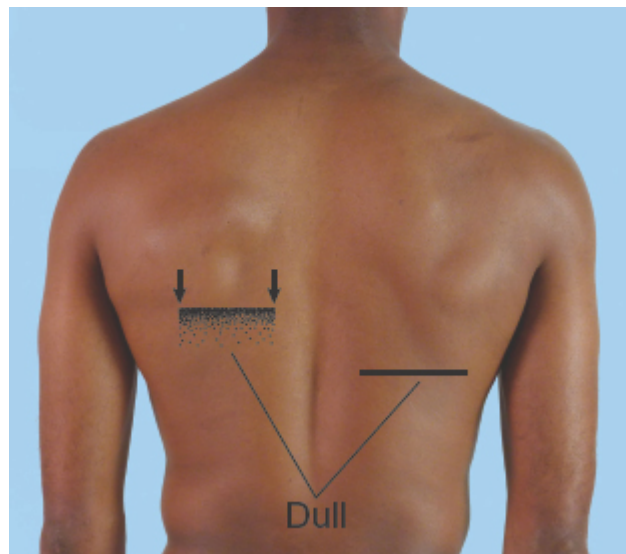

FIGURE 15-24. Absent descent of the diaphragm can indicate pleural effusion.

An abnormally high level suggests a pleural effusion or an elevated hemidiaphragm from atelectasis or phrenic nerve paralysis (Fig. 15-24).

Note that with this technique, you are identifying the boundary between the resonant lung tissue and the duller structures below the diaphragm. You are

not percussing the diaphragm itself. You can infer the probable location of the diaphragm from the level of dullness.

Now, estimate the extent of diaphragmatic excursion by determining the distance between the level of dullness on full expiration and the level of dullness on full inspiration, normally about 3 to 5.5 cm.²³

Auscultation.

Auscultation is the most important examination technique for assessing air flow through the tracheobronchial tree. Auscultation involves (1) listening to the sounds generated by breathing; (2) listening for any *adventitious* (added) sounds; and (3), if abnormalities are suspected, listening to the sounds of the patient's spoken or whispered voice as they are transmitted through the chest wall. Before beginning auscultation, ask the patient to cough once or twice to clear mild atelectasis or airway mucus that can produce unimportant added sounds.

Bedclothes, paper gowns, and even chest hair can generate confusing crackling sounds that interfere with auscultation. For chest hair, press harder or moisten the hair.

Listen to the breath sounds with the *diaphragm* of your stethoscope after instructing the patient to breathe deeply through an open mouth. Always place the stethoscope directly on the skin. Clothing alters the characteristics of the breath sounds and can introduce friction and added sounds.

Like auscultating over clothing, air movement through a partially obstructed nose or nasopharynx can also introduce abnormal sounds.

Use the *ladder pattern* suggested for percussion, moving from one side to the other and comparing symmetric areas of the lungs. Listen to at least one full breath—both inspiration and expiration—in each location. If you hear or suspect abnormal sounds, auscultate adjacent areas to assess the extent of any abnormality. If the patient becomes lightheaded from hyperventilation, allow the patient to take a few normal breaths.

Note the *intensity* of the breath sounds, which reflects the air flow rate at the mouth, and may vary from one area to another. Breath sounds are usually louder in the lower posterior lung fields. If the breath sounds seem faint, ask

the patient to breathe more deeply. Both shallow breathing and a thick chest wall can alter breath sound intensity.

Breath sounds may be decreased when air flow is decreased (as in obstructive lung disease or respiratory muscle weakness) or when the transmission of sound is poor (as in pleural effusion, pneumothorax, or COPD).

Is there a *silent gap* between the inspiratory and expiratory sounds?

A gap suggests **bronchial breath sounds**.





Listen for the *pitch*, *intensity*, and *duration* of the *inspiratory and expiratory sounds*. Are **vesicular breath sounds** distributed normally over the chest wall? Are breath sounds diminished, or are there bronchovesicular or bronchial breath sounds in unexpected places? If so, in what distribution?

Breath Sounds (Lung Sounds). Learn to identify breath sounds by their intensity, their pitch, and the relative duration of their inspiratory and expiratory phases (Box 15-4). Normal breath sounds are:

In cold or tense patients, watch for muscle contraction sounds—muffled, low-pitched rumbling, or roaring noises. Changing the patient's position may eliminate this noise. To reproduce these sounds on yourself, do a *Valsalva maneuver* (straining down) as you listen to your own chest.

- *Vesicular* are soft and low pitched. They are heard throughout inspiration, continue without pause through expiration, and then fade away about one third of the way through expiration.
- *Bronchovesicular*, with inspiratory and expiratory sounds about equal in length, are at times separated by a silent interval. Detecting differences in pitch and intensity is often easier during expiration.

Box 15-4. Characteristics of Breath Sounds

	Duration of Sounds	Intensity of Expiratory Sound	Pitch of Expiratory Sound	Locations Where Heard Normally
Vesicular* 	Inspiratory sounds last longer than expiratory sounds.	Soft	Relatively low	Over most of both lungs
Broncho-vesicular 	Inspiratory and expiratory sounds are almost equal.	Intermediate	Intermediate	Often in the first and second interspaces anteriorly and between the scapulae
Bronchial 	Expiratory sounds last longer than inspiratory ones.	Loud	Relatively high	Over the manubrium (larger proximal airways)
Tracheal 	Inspiratory and expiratory sounds are almost equal.	Very loud	Relatively high	Over the trachea in the neck

*The thickness of the bars indicates intensity; the steeper their incline, the higher the pitch.

Sources: Loudon R, Murphy LH. *Am Rev Respir Dis.* 1994;130:663; Bohadana A et al. *N Engl J Med.* 2014; 370:744; Wilkins RL et al. *Chest.* 1990;98:886; Schreur HJW et al. *Thorax.* 1992;47:674; Bettancourt PE et al. *Am J Resp Crit Care Med.* 1994;150:1921.

If bronchovesicular or bronchial breath sounds are heard in locations distant from those listed, suspect replacement of air-filled lung by fluid-filled or consolidated lung tissue.





See Table 15-6, Normal and Altered Breath and Voice Sounds, p. 482.

- *Bronchial* are louder, harsher and higher in pitch, with a short silence between inspiratory and expiratory sounds. Expiratory sounds last longer than inspiratory sounds.
- *Tracheal* are loud harsh sounds heard over the trachea in the neck.

Adventitious (Added) Sounds. Listen for any added, or *adventitious*, sounds that are superimposed on the usual breath sounds (Box 15-5). Detection of adventitious sounds—**crackles** (sometimes called *rales*), **wheezes**, and **rhonchi**—is an important focus of your examination, often leading to diagnosis of cardiac and pulmonary conditions.

For further discussion and other added sounds, see Table 15-7, Adventitious (Added) Lung Sounds: Causes and Qualities, pp. 483–484.

Box 15-5. Adventitious or Added Breath Sounds

Crackles (or Rales)	Wheezes and Rhonchi
Discontinuous	Continuous
<ul style="list-style-type: none">■ Intermittent, nonmusical, and brief■ Like dots in time■ <i>Fine crackles</i>: soft, high-pitched (~650 Hz), very brief (5–10 ms) 	<ul style="list-style-type: none">■ Sinusoidal, musical, prolonged (but not necessarily persisting throughout the respiratory cycle)■ Like dashes in time■ <i>Wheezes</i>: relatively high-pitched (≥400 Hz) with hissing or shrill quality (>80 ms) 
<ul style="list-style-type: none">■ <i>Coarse crackles</i>: somewhat louder, lower in pitch (~350 Hz), brief (15–30 ms) 	<ul style="list-style-type: none">■ <i>Rhonchi</i>: relatively low-pitched (150–200 Hz) with snoring quality (>80 ms) 

Sources: Loudon R, Murphy LH. *Am Rev Respir Dis*. 1994;130:663; Bohadana A et al. *N Engl J Med*. 2014;370:744.

Crackles can arise from abnormalities of the lung parenchyma (pneumonia, interstitial lung disease, pulmonary fibrosis, atelectasis, heart failure) or of the airways (bronchitis, bronchiectasis).

Wheezes arise in the narrowed airways of asthma, COPD, and bronchitis.

Many clinicians use the term “rhonchi” to describe sounds from secretions in large airways that may change with coughing.

If you hear crackles, especially those that do not clear after coughing, listen carefully for the following characteristics.^{25–30} These are clues to the underlying condition:

- *Loudness, pitch, and duration*, summarized as *fine* or *coarse* crackles
Fine late inspiratory crackles that persist from breath to breath suggest abnormal lung tissue.
- *Number*, few to many
- *Timing* in the respiratory cycle—inspiratory or expiratory?
- *Location* on the chest wall

The crackles of heart failure are usually best heard in the posterior inferior lung fields.

- *Persistence* of their pattern from breath to breath
- Any *change* after a cough or change in the patient’s position

Clearing of crackles, wheezes, or rhonchi after coughing or position change suggests inspissated secretions, seen in bronchitis or atelectasis.

In some normal people, crackles may be heard at the anterior lung bases after maximal expiration. Crackles in dependent portions of the lungs may also occur after prolonged recumbency.

If you hear wheezes or rhonchi, note their timing and location. Do they change with deep breathing or coughing? **Beware of the silent chest, in which air movement is minimal.**

In the advanced airway obstruction of severe asthma, wheezes and breath sounds may be absent due to low respiratory airflow (“silent chest”), a clinical emergency.

Note that tracheal sounds originating in the neck such as stridor and vocal cord dysfunction can be transmitted to the chest and mistaken for wheezing, leading to inappropriate or delayed treatment.

Stridor and laryngeal sounds are loudest over the neck, whereas true wheezes and rhonchi are faint or absent over the neck.³⁰

Note any *pleural friction rubs*, which are coarse, grating biphasic sounds heard primarily during expiration.

Pleural friction rubs may be heard in pleurisy, pneumonia, and pulmonary embolism.

Transmitted Voice Sounds. If you hear abnormally located bronchovesicular or bronchial breath sounds, assess transmitted voice sounds using the three techniques below. With the diaphragm of your stethoscope, listen in symmetric areas over the chest wall for abnormal vocal resonances suspicious for pneumonia or pleural effusion.

Increased transmitted voice sounds suggest that embedded airways are blocked by inflammation or secretions.³⁰ See **Table 15-6, Normal and Altered Breath and Voice Sounds**, p. 482.

- ***Egophony.*** Ask the patient to say “ee.” You will normally hear a muffled long E sound.

If “ee” sounds like “A” and has a nasal bleating quality, an E-to-A change, or *egophony*, is present.

- ***Bronchophony.*** Ask the patient to say “ninety-nine.” Normally the sounds transmitted through the chest wall are muffled and indistinct. Louder voice sounds are called bronchophony.

Localized **bronchophony** and egophony are seen in lobar consolidation from pneumonia. In patients with fever and cough, the presence of bronchial breath sounds and egophony more than triples the likelihood of pneumonia.²⁴

- *Pectoriloquy*. Ask the patient to whisper “ninety-nine” or “one-two-three.” The whispered voice is normally heard faintly and indistinctly, if at all.

Louder, clearer whispered sounds are called **whispered pectoriloquy**.

Anterior Chest

With the patient supine, examine the anterior thorax and lungs. For women, this position allows the breasts to be gently displaced. When examined in the supine position, the patient should lie comfortably with the arms somewhat abducted. If the patient is having difficulty breathing, raise the head of the examining table or the bed to increase respiratory excursion and ease of breathing.

Persons with severe COPD may prefer to sit leaning forward, with lips pursed during exhalation and arms supported on their knees or a table.

Inspection.

Observe the shape of the patient’s chest and the movement of the chest wall. Note:

- *Deformities* or *asymmetry* of the thorax

See Table 15-5, Deformities of the Thorax, p. 481.

- Abnormal *retraction* of the lower intercostal spaces during inspiration, or any supraclavicular retraction

Abnormal retraction occurs in severe asthma, COPD, or upper airway obstruction.

- Local *lag* or *impairment* in respiratory movement

Lag occurs in underlying diseases of the lung or pleura.

Palpation.

Palpate the anterior chest wall and perform the following techniques.

- Identify any *tender areas*.

Tender pectoral muscles or costal cartilages suggest, but do not prove, that chest pain has a localized musculoskeletal origin.

- Assess for the presence of *bruising*, *sinus tracts*, or other *skin changes*.
- Assess *chest expansion*. Place your thumbs along each costal margin, your hands along the lateral rib cage (Fig. 15-25). As you position your hands, slide them medially a bit to raise loose skin folds between your thumbs. Ask the patient to inhale deeply. Observe how far your thumbs diverge as the thorax expands and feel for the extent and symmetry of respiratory movement.



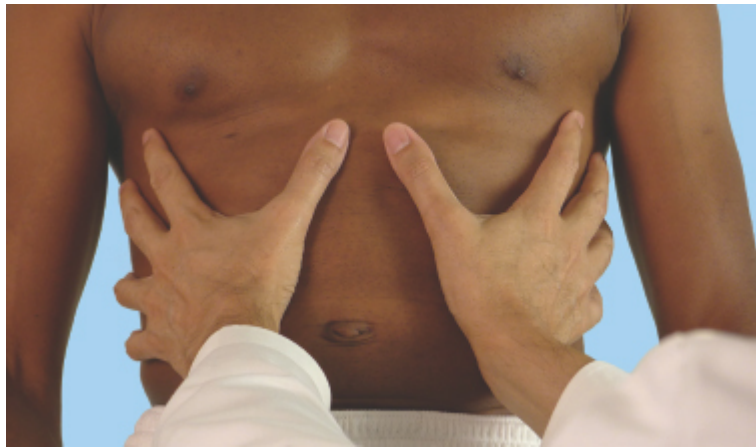

FIGURE 15-25. Assessing chest expansion anteriorly.

- Assess *tactile fremitus*. If needed, compare both sides of the chest, using the ball or ulnar surface of your hand. Fremitus is usually decreased or absent over the precordium. When examining a woman, gently displace the breasts as necessary (Fig. 15-26).

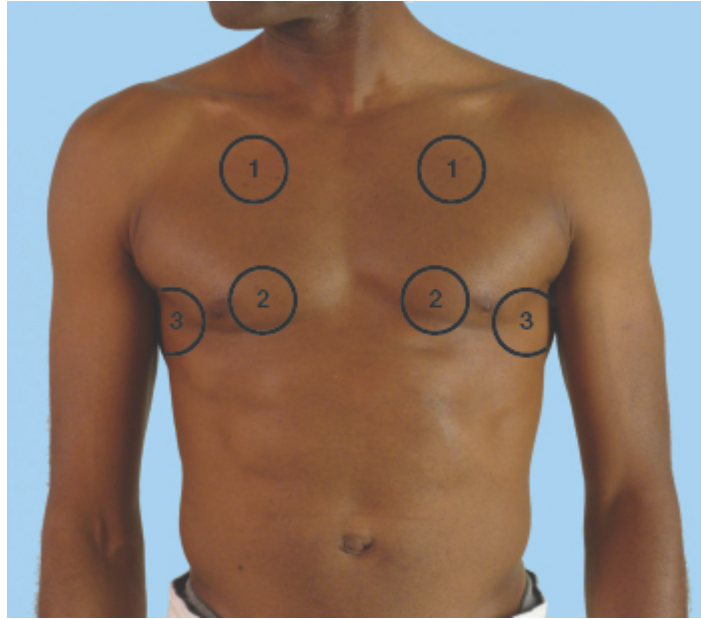

FIGURE 15-26. Locations for palpating tactile fremitus in the anterior chest.

Percussion.

If clinically indicated, percuss the anterior and lateral chest, again comparing both sides ([Fig. 15-27](#)). The heart normally produces an area of dullness to the left of the sternum from the third to the fifth interspaces. In a woman, to enhance percussion, gently displace the breast with your left hand while percussing with the right or ask the patient to move the breast for you.

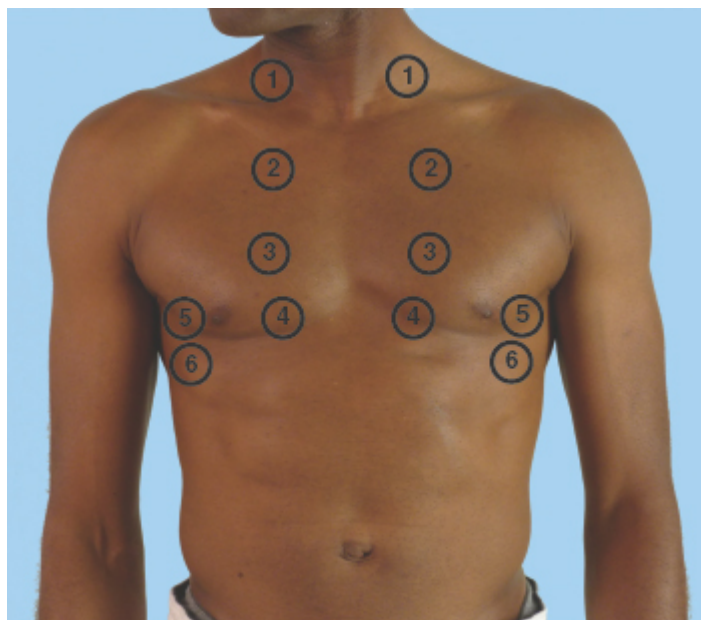

FIGURE 15-27. Ladder pattern for palpating and percussing the anterior chest.

Dullness represents airway obstruction from inflammation or secretions. Because pleural fluid usually sinks to the lowest part of the pleural space (posteriorly in a supine patient), only a very large effusion can be detected anteriorly.

The hyperresonance of COPD may obscure dullness over the heart.

The dullness of right middle lobe pneumonia typically occurs behind the right breast. Unless you displace the breast, you may miss the abnormal percussion note.

- Identify and locate any area with an *abnormal percussion note*.
- Percuss for *liver dullness* and *gastric tympany*. With your pleximeter finger above and parallel to the expected upper border of liver dullness, percuss in progressive steps downward in the right midclavicular line (Fig. 15-28). Identify the upper border of liver dullness. This is the method you will use to estimate the size of the liver. As you percuss down the chest on the left, the *resonance of normal lung* usually changes to the *tympany of the gastric air bubble*.

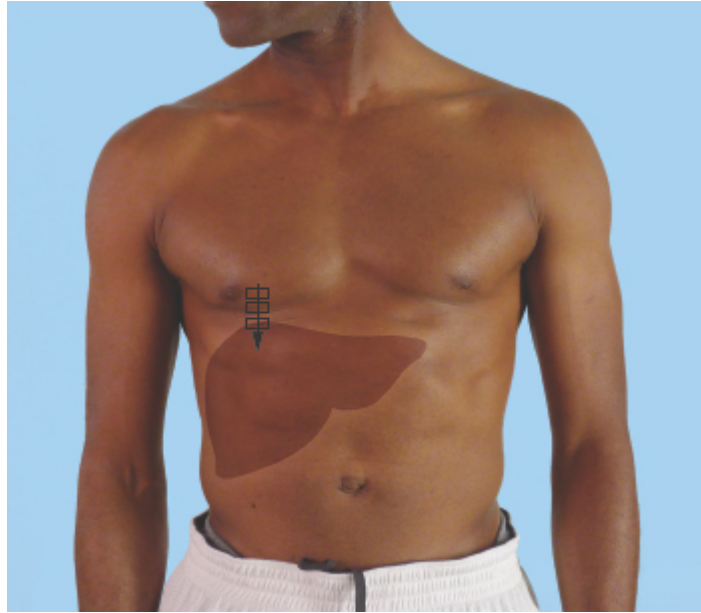

FIGURE 15-28. Percussing for liver dullness and gastric tympany.

The hyperinflated lung of COPD often displaces the upper border of the liver downward and lowers the level of diaphragmatic dullness posteriorly.

Auscultation.

Listen to the chest anteriorly and laterally as the patient breathes with mouth open, and somewhat more deeply than normal. Compare symmetric areas of the lungs, using the pattern suggested for percussion and extending it to adjacent areas, if indicated.

- Listen to the *breath sounds*, noting their intensity and identifying any variations from normal vesicular breathing. Breath sounds are usually louder in the upper anterior lung fields. Bronchovesicular breath sounds may be heard over the large airways, especially on the right.
- Identify any *adventitious sounds*, time them in the respiratory cycle, and locate them on the chest wall. Do they clear with deep breathing?
- If clinically indicated, listen for *transmitted voice sounds*.

See [Table 15-7](#), *Adventitious (Added) Lung Sounds: Causes and Qualities*, pp. 483–484, and [Table 15-8](#), *Physical Findings in Selected Chest Disorders*, pp. 485–486.

SPECIAL TECHNIQUES

Clinical Assessment of Pulmonary Function

Walk tests are practical, simple ways to assess cardiopulmonary function commonly used in rehabilitation and pre- and postoperative settings. The 2002 American Thoracic Society guidelines that standardize the 6-minute walk test continue to predict clinical outcomes in most patients with COPD.^{31,32} The test is easy to administer and requires only a 100-foot hallway. It measures “the distance that a patient can quickly walk on a flat, hard surface in a period of 6 minutes” and provides a global evaluation of the pulmonary and cardiovascular systems, neuromuscular units, and muscle metabolism.³³

Forced Expiratory Time

This test assesses the expiratory phase of breathing, which is typically slowed in obstructive pulmonary disease. Ask the patient to take a deep breath in and then breathe out as quickly and completely as possible with mouth open. Listen over the trachea with the diaphragm of a stethoscope and time the audible expiration. Try to get three consistent readings, allowing a short rest between efforts, if necessary.

Patients \geq age 60 years with a forced expiratory time of \geq 9 seconds are four times more likely to have COPD.³⁴

Identification of a Fractured Rib

Local pain and tenderness of one or more ribs raise the question of fracture. By compression of the chest in the AP plane, you can help to distinguish a fracture from a soft-tissue injury. With one hand on the sternum and the other on the thoracic spine, squeeze the chest. Ask “Is this painful, and where?”

An increase in the local pain (distant from your hands) suggests rib fracture rather than just soft-tissue injury.

RECORDING YOUR FINDINGS

Note that initially you may use sentences to describe your findings; later you will use phrases.

Recording the Thorax and Lungs Examination

“Thorax is symmetric with good expansion. Lungs resonant. Breath sounds vesicular; no crackles, wheezes, or rhonchi. Diaphragms descend 4 cm bilaterally.”

OR

“Thorax symmetric with moderate kyphosis and increased AP diameter, decreased expansion. Lungs are hyperresonant. Breath sounds distant with delayed expiratory phase and scattered expiratory wheezes. Fremitus decreased; no bronchophony, egophony, or whispered pectoriloquy. Diaphragms descend 2 cm bilaterally.”

HEALTH PROMOTION AND COUNSELING: EVIDENCE AND RECOMMENDATIONS

Important Topics for Health Promotion and Counseling

Lung cancer screening

Latent tuberculosis

Screening for obstructive sleep apnea (OSA)

Tobacco cessation (See [Chapter 6](#), Health Maintenance and Screening, pp. 178–179.)

Immunizations—influenza and streptococcal pneumonia vaccines (See [Chapter 6](#), Health Maintenance and Screening, pp. 183–188.)

These findings suggest COPD.

Lung Cancer

Epidemiology.

Lung cancer is the second most frequently diagnosed cancer in the United States and the leading cause of cancer death for both men and women.³⁵ More people die of lung cancer than of colon, breast, and prostate cancer combined. More than 230,000 new cases and nearly 155,000 deaths (accounting for about 25% of all cancer deaths) were expected in 2018. However, incidence rates and death rates have been decreasing over the past few decades concurrent with a decline in smoking rates.^{36,37} Cigarette smoking is far and away the leading risk factor for lung cancer, accounting for about 85% of lung cancer cases.³⁸ Radon, an invisible, odorless, radioactive gas released from soil and rocks in the ground, is the second leading cause of lung cancer in the United States. Other environmental and occupational exposures include second-hand smoke, asbestos, diesel exhaust, heavy metals, organic chemicals, ionizing radiation, and air pollution. Lung cancer also has a familial risk, especially if the relative was diagnosed at a younger age.

Prevention.

Longer smoking histories and greater number of cigarettes smoked are associated with higher lung cancer risk. Tobacco cessation and prevention (see [Chapter 6](#), Health Maintenance and Screening, pp. 178–179) will have the greatest effect on reducing the burden of lung cancer.

Screening.

Screening for lung cancer is an appealing strategy because cancers diagnosed at an early stage (confined to the lung) have a 56% 5-year relative survival compared to a dismal 4.5% relative survival for cancers diagnosed at a distant stage (metastatic).³⁶ Unfortunately, only 16% of lung cancers are diagnosed at an early stage. Numerous studies conducted over many years have shown that lung cancer screening with chest x-ray or sputum cytology is not effective.³⁹ In 2011, however, the National Lung Screening Trial (NLST) showed that 3 years of annual screening with low-dose computed

tomography (LDCT) reduced the risk of dying from lung cancer compared to chest X-ray screening by 20% after nearly 7 years of follow-up.⁴⁰

The U.S. Preventive Services Task Force (USPSTF) has given lung cancer screening with LDCT a B rating, meaning that there is a net benefit to offering screening.⁴¹ Annual LDCT screening is recommended for current smokers (or those who have quit within the last 15 years) if they have smoked an average of one pack of cigarettes for 30 years and are aged 55 to 80. The American Cancer Society also recommends annual screening, though only until age 74.⁴² Both organizations agree that all current smokers should be counseled about smoking cessation and offered smoking cessation interventions. Screening with LDCT was also shown to have some downsides that need to be considered such as false-positive results (about one out of four CT scans in the NLST), overdiagnosis, and incidental findings. This may lead to additional tests and possibly more invasive procedures. Before offering screening, clinicians should engage patients in discussions about the potential benefits, limitations, and harms of screening—and emphasize that screening is not a substitute for smoking cessation.

Latent Tuberculosis

Epidemiology.

One fourth of the world's population is infected with tuberculosis, and there are about 1.7 million tuberculosis-related deaths worldwide. As opposed to persons with active tuberculosis, persons with latent tuberculosis have no symptoms and are not contagious. However, they may develop active tuberculosis if they do not receive treatment for their latent tuberculosis infection. Based on a positive tuberculin skin test (TST), an estimated 5% of the overall U.S. population has latent tuberculosis.⁴³ The estimated prevalence, though, among the foreign-born U.S. population is over 20%. Immunocompetent patients with latent tuberculosis have a 5% to 10% lifetime risk of developing active tuberculosis. Risk for latent tuberculosis is increased for those born in or previously residing in countries with high tuberculosis prevalence and those living in high-risk settings such as homeless shelters or correctional facilities.

Screening.

Screening tests include the TST and interferon-gamma release assay (IGRA) blood tests. The TST requires intradermal placement of purified protein derivative and interpretation of response 48 to 72 hours later. The skin test reaction is measured in millimeters of *induration* (a palpable, raised, hardened area or swelling). The presence of induration indicates a positive result. IGRA requires a single venous blood sample and laboratory processing within 8 to 30 hours after collection. Both tests are moderately sensitive but highly specific for detecting latent tuberculosis. The USPSTF issued a grade B recommendation favoring screening for latent tuberculosis in asymptomatic adults at increased risk for tuberculosis.⁴⁴ The USPSTF cited evidence that treating latent tuberculosis was moderately beneficial in preventing progression to active disease and that the harms from screening and treatment were small. The primary harm of treatment is hepatotoxicity.

Obstructive Sleep Apnea

Epidemiology.

Obstructive sleep apnea (OSA) is a disorder characterized by repeated episodes of upper airway collapse, particularly during rapid eye movement (REM) sleep, leading to hypoxemia and disrupted sleep.²⁰ OSA can cause excessive daytime sleepiness, which increases risk for motor vehicle and occupational accidents, and is associated with higher risks for cognitive impairment, diabetes, cardiovascular morbidity, and all-cause mortality. The estimated prevalence of OSA in adults ages 30 to 70 is about 15% for men and 5% for women, though OSA is often undiagnosed.⁴⁵ Risk factors for OSA include obesity, male sex, older age, craniofacial and upper airway abnormalities, and being postmenopausal. Symptoms suggesting OSA include excessive daytime sleepiness (which can be assessed with the Epworth sleepiness scale⁴⁶ shown in [Box 15-6](#)), loud snoring, or choking or gasping during sleep.²⁰

Asymptomatic patients with morbid obesity or refractory hypertension may also have OSA. The definitive diagnosis is made by polysomnography performed in a sleep lab that measures brain waves, airflow, respiratory effort, oxygenation, and heart rhythms. Severity of OSA is based on the hourly number of episodes of apnea (breathing cessation for ≥ 10 seconds) and hypopnea (breathing flow reduction for ≥ 10 seconds accompanied by oxygen desaturation or sleep arousal).⁴⁷ Home sleep apnea testing devices,

measuring at least airflow, respiratory effort, and oxygenation, are increasingly being used to diagnose OSA. The primary treatment for OSA is positive airway pressure, delivered through either continuous (CPAP), bilevel (BPAP), or autotitrating (APAP) machines. Other management strategies include mandibular advancement devices; weight reduction, including bariatric surgery; and a variety of airway surgeries.⁴⁵ While treatment can improve symptoms of sleepiness, improve airflow, and lower blood pressure, evidence is insufficient to determine whether it prevents cardiovascular events or all-cause mortality.

Box 15-6. Epworth Sleepiness Scale

Consider how you have felt over the past week or two. How likely are you to doze off or fall asleep in the following situations?

0 = Never

1 = Slight chance

2 = Moderate chance

3 = High chance

Situation	Score
Sitting and reading	
Watching television	
Sitting inactive in a public space (e.g., theater or meeting)	
As a passenger in a car for an hour without a break	
Lying down in the afternoon when able	
Sitting quietly after lunch without alcohol	
In a car while stopped for a few minutes in traffic	
	Total:

Scores >10 are consistent with excessive daytime sleepiness.

Source: Adapted from Johns MW. *Sleep*. 1991;14(6):540–545. Reproduced by permission from American Sleep Disorders Association and Sleep Research Society.

Screening.

In 2017, the USPSTF concluded that the evidence was insufficient to assess the balance of benefits and harms of screening asymptomatic adults for OSA

and issued a grade I recommendation.⁴⁸ However, the American College of Physicians offered weak recommendations for ordering sleep studies in patients with unexplained daytime somnolence or in patients suspected to have OSA.⁴⁹ The American Academy of Sleep Medicine recommends obtaining sleep histories and evaluating clinical risk factors, including obesity, upper airway narrowing, and comorbidities highly co-prevalent with OSA, during routine health maintenance examinations.⁵⁰ Patients at high risk for OSA should undergo a sleep evaluation. A number of screening questionnaires and clinical prediction tools have been developed to assess whether patients are likely to have OSA, including the STOP-Bang Questionnaire (Box 15-7).⁵¹ In a sleep clinic population, positive responses to five or more items have a 96% positive predictive value for OSA.⁵² However, the diagnostic performance of these questionnaires and tools has not been adequately evaluated in primary care settings.⁴⁸

Box 15-7. STOP-Bang

STOP

S: Do you *snore* loudly (louder than talking or loud enough to be heard through closed doors)?

T: Do you often feel *tired*, fatigued, or sleepy during the day?

O: Has anyone *observed* you stop breathing during the day?

P: Do you have or are you being treated for high blood *pressure*?

Bang

B: *Body* mass index >35 kg/m²

A: *Age* >50 years?

N: *Neck* circumference >40 cm (16 in)?

G: *Gender* male?

Source: Reprinted from Chung F et al. *Br J Anaesth*. 2012;108(5):768–775. Copyright © 2012 Elsevier. With permission.

Table 15-1. Dyspnea

Problem	Process	Timing	Factors That Aggravate	Factors That Relieve	Associated Symptoms	Setting
Left-Sided Heart Failure (Left Ventricular Failure or Mitral Stenosis)	Elevated pressure in pulmonary capillary bed with transudation of fluid into interstitial spaces and alveoli, decreased compliance (increased stiffness) of the lungs, increased work of breathing	Dyspnea may progress slowly, or suddenly as in acute pulmonary edema	Exertion, lying down	Rest, sitting up, though dyspnea may become persistent	Often cough, orthopnea, paroxysmal nocturnal dyspnea; sometimes wheezing	History of heart disease or its predisposing factors
Chronic Bronchitis	Excessive mucus production in bronchi, followed by chronic obstruction of airways	Chronic productive cough followed by slowly progressive dyspnea	Exertion, inhaled irritants, respiratory infections	Expectoration; rest, though dyspnea may become persistent	Chronic productive cough, recurrent respiratory infections; wheezing may develop	History of smoking, air pollutants, recurrent respiratory infections; often present with COPD
Chronic Obstructive Pulmonary Disease (COPD)	Overdistention of air spaces distal to terminal bronchioles, with destruction of alveolar septa, alveolar enlargement, and limitation of expiratory air flow	Slowly progressive dyspnea; relatively mild cough later	Exertion	Rest, though dyspnea may become persistent	Cough, with scant mucoid sputum	History of smoking, air pollutants, sometimes a familial deficiency in α_1 -antitrypsin
Asthma	Reversible bronchial hyperresponsiveness involving release of inflammatory mediators, increased airway secretions, and bronchoconstriction	Acute episodes, separated by symptom-free periods. Nocturnal episodes common	Variable, including allergens, irritants, respiratory infections, exercise, cold, and emotion	Separation from aggravating factors	Wheezing, cough, tightness in chest	Environmental conditions
Diffuse Interstitial Lung Diseases (e.g., Sarcoidosis, Widespread Neoplasms, Idiopathic Pulmonary Fibrosis, and Asbestosis)	Abnormal and widespread infiltration of cells, fluid, and collagen into interstitial spaces between alveoli; many causes	Progressive dyspnea, which varies in its rate of development with the cause	Exertion	Rest, though dyspnea may become persistent	Often weakness, fatigue; cough less common than in other lung diseases	Varied; exposure to trigger substances
Pneumonia	Infection of lung parenchyma from the respiratory bronchioles to the alveoli	An acute illness, timing varies with the causative agent	Exertion, smoking	Rest, though dyspnea may become persistent	Pleuritic pain, cough, sputum, fever, though not necessarily present	Varied
Spontaneous Pneumothorax	Leakage of air into pleural space through blebs on visceral pleura, with resulting partial or complete collapse of the lung	Sudden onset of dyspnea			Pleuritic pain, cough	Often a previously healthy young adult or adult with emphysema
Acute Pulmonary Embolism	Sudden occlusion of part of pulmonary arterial tree by a blood clot that usually originates in deep veins of legs or pelvis	Sudden onset of tachypnea, dyspnea	Exertion	Rest, though dyspnea may become persistent	Often none; retrosternal oppressive pain if massive occlusion; pleuritic pain, cough, syncope, hemoptysis, and/or unilateral leg swelling and pain from instigating deep vein thrombosis; anxiety (see below)	Postpartum or postoperative periods; prolonged bed rest; heart failure, chronic lung disease, and fractures of hip or leg; deep venous thrombosis (often not clinically apparent); also hypercoagulability, hereditary (i.e., protein C, S, factor V Leiden deficiency) or acquired (e.g., cancer, hormonal therapy)
Anxiety with Hyperventilation	Overbreathing, with resultant respiratory alkalosis and fall in arterial partial pressure of carbon dioxide ($p\text{CO}_2$)	Episodic, often recurrent	Often occurs at rest; an upsetting event may not be evident	Breathing in and out of a paper or plastic bag may help	Sighing, lightheadedness, numbness or tingling of the hands and feet, palpitations, chest pain	Other manifestations of anxiety may be present, such as chest pain diaphoresis, palpitations

Sources: Parshall MB et al. *Am J Respir Crit Care Med*. 2012;185:435. Wenzel RP, Fowler AA. *N Engl J Med*. 2006;355:2125. Badgett RG et al. *Am J Med*. 1993;94:188. Hallgren DS, Seneff G. *JAMA*. 1995;273:65. Struss SE et al. *JAMA*. 2002;288:1583. Poustchi FA. *Ann Intern Med*. 2007;146:ITC-1. Litwin M. *Ann Intern Med*. 2011;154:ITC4-1. Newswolner DR. *N Engl J Med*. 2010;362:1407. Global Strategy for the Diagnosis, Management and prevention of COPD. Global Initiative for Chronic Obstructive Lung Disease (GOLD) 2017. Available from: <http://goldcopd.org>. Accessed April 28, 2018. Nadelmann M. *Ann Intern Med*. 2009;151:ITC4-1. ITC4-16. Agrullo G, Becattini C. *N Engl J Med*. 2010;363:260. Katendahl DA. *Prim Care Companion J Clin Psychiatry*. 2008;10:376.

Table 15-2. Cough and Hemoptysis

Problem Cough and Associated Symptoms and Setting Sputum

Acute Inflammation

Laryngitis

Dry cough, may become productive of variable amounts of sputum

Acute fairly minor illness with hoarseness. Often associated with viral rhinosinusitis.

Acute Bronchitis

Cough, may be dry or productive

Acute, often viral, illness generally without fever or dyspnea; at times with burning retrosternal discomfort.

<i>Mycoplasma and Viral Pneumonias</i>	Dry hacking cough, may become productive of mucoid sputum	Acute febrile illness, often with malaise, headache, and possibly dyspnea.
<i>Bacterial Pneumonias</i>	Sputum is mucoid or purulent; may be blood-streaked, diffusely pinkish, or rusty	Acute illness with chills, often high fever, dyspnea, and chest pain. Commonly from <i>Streptococcus pneumoniae</i> ; <i>Haemophilus influenzae</i> ; <i>Moraxella catarrhalis</i> ; <i>Klebsiella pneumoniae</i> in alcoholism, especially if underlying smoking, chronic bronchitis, and COPD; cardiovascular disease; diabetes.

Chronic Inflammation

<i>Postnasal Drip</i>	Chronic cough; sputum mucoid or mucopurulent	Postnasal discharge may be seen in posterior pharynx. Associated with allergic rhinitis, with or without sinusitis.
<i>Chronic Bronchitis</i>	Chronic cough; sputum mucoid to purulent, may be blood-streaked or even bloody	Often with recurrent wheezing and dyspnea, and prolonged history of tobacco abuse.
<i>Bronchiectasis</i>	Chronic cough; sputum purulent, often copious and foul-smelling; may be blood-streaked or bloody	Recurrent bronchopulmonary infections common; sinusitis may coexist.
<i>Pulmonary Tuberculosis</i>	Cough, dry or with mucoid or purulent sputum; may be blood-streaked or bloody	Early, no symptoms. Later, anorexia, weight loss, fatigue, fever, and night sweats.
<i>Lung Abscess</i>	Sputum purulent and foul-smelling; may be bloody	Usually from aspiration pneumonia with fever and infection from oral anaerobes and poor dental hygiene; often with dysphagia or episode of impaired consciousness.
<i>Asthma</i>	Cough, at times with thick mucoid sputum, especially near end of an attack	Episodic wheezing and dyspnea, but cough may occur alone. Often with a history of allergies.
<i>Gastroesophageal Reflux</i>	Chronic cough, especially at night	Wheezing, especially at night (often mistaken for asthma), early morning hoarseness, and

	or early in the morning	repeated attempts to clear the throat. Often with heartburn and regurgitation.
Neoplasm		
<i>Lung Cancer</i>	Cough, dry to productive; sputum may be blood-streaked or bloody	Commonly with dyspnea, weight loss, and history of tobacco abuse.
Cardiovascular Disorders		
<i>Left Ventricular Failure or Mitral Stenosis</i>	Often dry, especially on exertion or at night; may progress to the pink frothy sputum of pulmonary edema or to frank hemoptysis	Dyspnea, orthopnea, paroxysmal nocturnal dyspnea.
<i>Pulmonary Embolism</i>	Dry cough, at times with hemoptysis	Tachypnea, chest or pleuritic pain, dyspnea, fever, syncope, anxiety; factors that predispose to deep venous thrombosis.
Irritating Particles, Chemicals, Gases or	Variable. There may be a latent period between exposure and symptoms.	Exposure to irritants. Eyes, nose, and throat may be affected.
<p><i>Sources: Irwin RS, Madison JM. N Engl J Med. 2000;343:1715; Metlay JP et al. JAMA. 1997;378:1440; Neiderman M. Ann Intern Med. 2009;151:ITC4–1; Barker A. N Engl J Med. 2002;346:1383; Wenzel RP, Fowler AA. N Engl J Med. 2006;355:2125; Kerlin MP. Ann Intern Med. 2014;160:ITC3–1; Escalante P. Ann Intern Med. 2009;150:ITC6–1; Agnelli G, Becattini C. N Engl J Med. 2010;363:266.</i></p>		

Table 15-3. Chest Pain

Problem	Process	Location	Quality	Severity	Problem	Timing	Factors That Aggravate	Factors That Relieve	Associated Symptoms
Cardiovascular					Cardiovascular				
<i>Angina Pectoris</i>	Temporary myocardial ischemia, usually secondary to coronary atherosclerosis	Retrosternal or across the anterior chest; often radiates to the shoulders, arms, neck, lower jaw, or upper abdomen	Pressing, squeezing, tight, heavy, occasionally burning	Mild to moderate, sometimes perceived as discomfort rather than pain	<i>Angina Pectoris</i>	Usually 1–3 min but up to 10 min. Prolonged episodes up to 20 min	Often exertion, especially in the cold; meals; emotional stress. May occur at rest	Often, but not always, rest, nitroglycerin	Sometimes dyspnea, nausea, sweating
<i>Myocardial Infarction</i>	Prolonged myocardial ischemia, resulting in irreversible muscle damage or necrosis	Same as in angina	Same as in angina	Often, but not always, a severe pain	<i>Myocardial Infarction</i>	20 min to several hours	Not always triggered by exertion	Not relieved by rest	Dyspnea, nausea, vomiting, sweating, weakness
<i>Pericarditis</i>	Irritation of parietal pleura adjacent to the pericardium	Retrosternal or left precordial, may radiate to the tip of left shoulder	Sharp, knifelike	Often severe	<i>Pericarditis</i>	Persistent	Breathing, changing position, coughing, lying down, sometimes swallowing	Sitting forward may relieve it	Seen in autoimmune disorders, postmyocardial infarction, viral infection, chest irradiation
<i>Aortic Dissection</i>	A splitting within the layers of the aortic wall, allowing passage of blood to dissect a channel	Anterior or posterior chest, radiating to the neck, back, or abdomen	Ripping, tearing	Very severe	<i>Aortic Dissection</i>	Abrupt onset, early peak, persistent for hours or more	Hypertension		If thoracic, hoarseness, dysphagia; also syncope, hemiplegia, paraplegia
Pulmonary					Pulmonary				
<i>Pleuritic Pain</i>	Inflammation of the parietal pleura, as in pleurisy, pneumonia, pulmonary infarction, or neoplasm; rarely, subdiaphragmatic abscess	Chest wall overlying the process	Sharp, knifelike	Often severe	<i>Pleuritic Pain</i>	Persistent	Deep inspiration, coughing, movements of the trunk		Of the underlying illness
Gastrointestinal and Other					Gastrointestinal and Other				
<i>Gastrointestinal Reflux Disease</i>	Irritation or inflammation of the esophageal mucosa due to reflux of gastric acid from lowered esophageal sphincter tone	Retrosternal, may radiate to the back	Burning, may be squeezing	Mild to severe	<i>Gastrointestinal Reflux Disease</i>	Variable	Large meal; bending over, lying down	Antacids, sometimes belching	Sometimes regurgitation, dysphagia; also cough, laryngitis, asthma
<i>Diffuse Esophageal Spasm</i>	Motor dysfunction of the esophageal muscle	Retrosternal, may radiate to the back, arms, and jaw	Usually squeezing	Mild to severe	<i>Diffuse Esophageal Spasm</i>	Variable	Swallowing of food or cold liquid; emotional stress	Sometimes nitroglycerin	Dysphagia
<i>Chest Wall Pain, Costochondritis</i>	Variable, including trauma, inflammation of costal cartilage	Often below the left breast or along the costal cartilages	Stabbing, sticking, or dull, aching	Variable	<i>Chest Wall Pain, Costochondritis</i>	Fleeting to hours or days	Coughing; movement of chest, trunk, arms		Often local tenderness
<i>Anxiety, Panic Disorder</i>	Unclear	Precordial, below the left breast, or across the anterior chest	Stabbing, sticking, or dull, aching	Variable	<i>Anxiety, Panic Disorder</i>	Fleeting to hours or days	May follow effort, emotional stress		Breathlessness, palpitations, weakness, anxiety

Note: Chest pain may be referred from extrathoracic structures in the neck (arthritis) and abdomen (biliary colic, acute cholecystitis).

Note: Chest pain may be referred from extrathoracic structures in the neck (arthritis) and abdomen (biliary colic, acute cholecystitis).

Table 15-4. Abnormalities in Rate and Rhythm of Breathing

When observing respiratory patterns, note the rate, depth, and regularity of the patient's breathing. Traditional terms, such as tachypnea, are given below so that you will understand them, but simple descriptions are recommended.



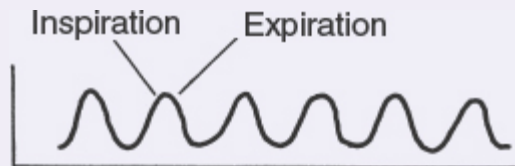

Normal

The respiratory rate is about 14–20 per min in normal adults and up to 44 per min in infants.



Rapid Shallow Breathing (*Tachypnea*)

Rapid shallow breathing has numerous causes, including salicylate intoxication, restrictive lung disease, pleuritic chest pain, and an elevated diaphragm.



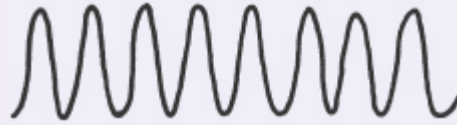

Rapid Deep Breathing (*Hyperpnea, Hyperventilation*)

In *hyperpnea*, rapid deep breathing occurs in response to metabolic demand from causes such as exercise, high altitude, sepsis, and anemia. In *hyperventilation*, this pattern is independent of metabolic demand, except in respiratory acidosis. Lightheadedness and tingling may arise from decreased CO₂ concentration. In the comatose patient, consider hypoxia, or hypoglycemia affecting the midbrain or pons. *Kussmaul breathing* is compensatory overbreathing due to systemic acidosis. The breathing rate may be fast, normal, or slow.



Slow Breathing (*Bradypnea*)

Slow breathing with or without an increase in tidal volume that maintains alveolar ventilation. Abnormal alveolar hypoventilation without increased tidal volume can arise from uremia, drug-induced respiratory depression, and increased intracranial pressure.



Cheyne–Stokes Breathing

Periods of deep breathing alternate with periods of *apnea* (no breathing). This pattern is normal in children and older adults during sleep. Causes include heart failure, uremia, drug-induced respiratory depression, and brain injury (typically bihemispheric).



Ataxic Breathing (*Biot Breathing*)

Breathing is irregular—periods of apnea alternate with regular deep breaths which stop suddenly for short intervals. Causes include meningitis, respiratory depression, and brain injury, typically at the medullary level.



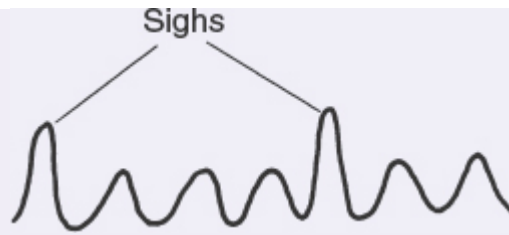

Sighing Respiration

Breathing punctuated by frequent sighs suggests *hyperventilation syndrome*—a common cause of dyspnea and dizziness. Occasional sighs are normal.



Obstructive Breathing

In obstructive lung disease, expiration is prolonged due to narrowed airways increase the resistance to air flow. Causes include asthma, chronic bronchitis, and COPD.

Table 15-5. Deformities of the Thorax



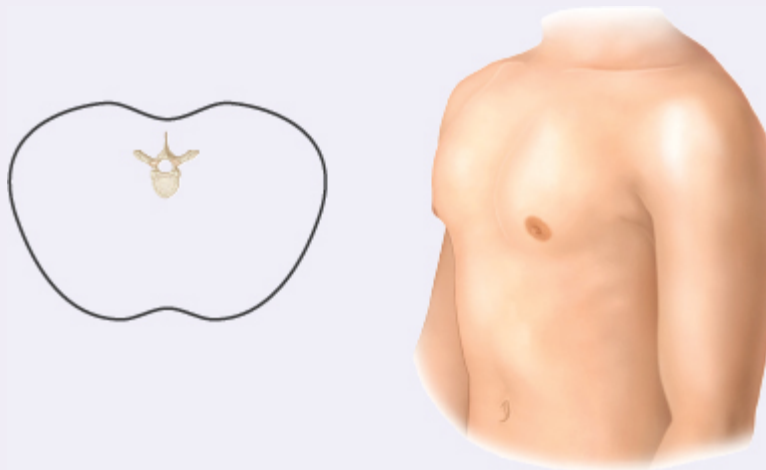

Normal Adult

The lateral diameter of the thorax in the normal adult is greater than its AP diameter. The ratio of its AP diameter to the lateral diameter is normally ~0.7 up to 0.9 and increases with aging.⁴³



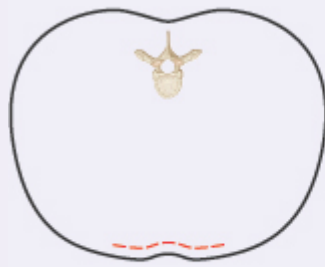

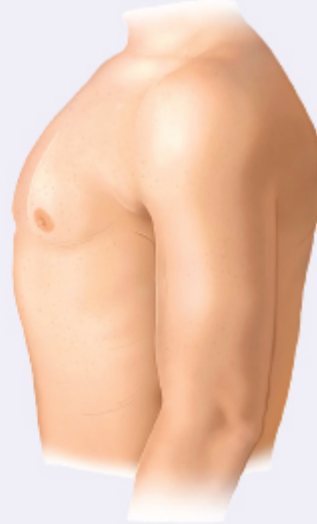

Barrel Chest

There is an increased AP diameter. This shape is normal during infancy, and often accompanies aging and chronic obstructive pulmonary disease.



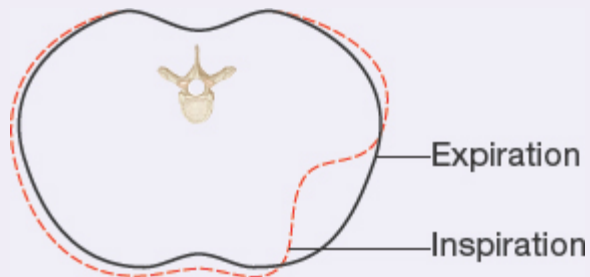

Traumatic Flail Chest

Multiple rib fractures may result in paradoxical movements of the thorax. As descent of the diaphragm decreases intrathoracic pressure, on inspiration, the injured area caves inward; on expiration, it moves outward.



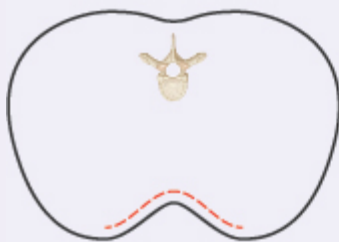

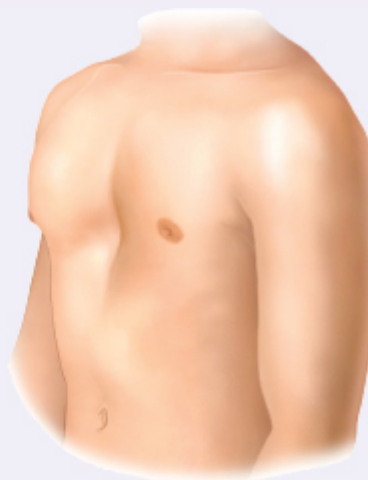

Funnel Chest (*Pectus Excavatum*)

Note depression in the lower portion of the sternum. Compression of the heart and great vessels may cause murmurs.



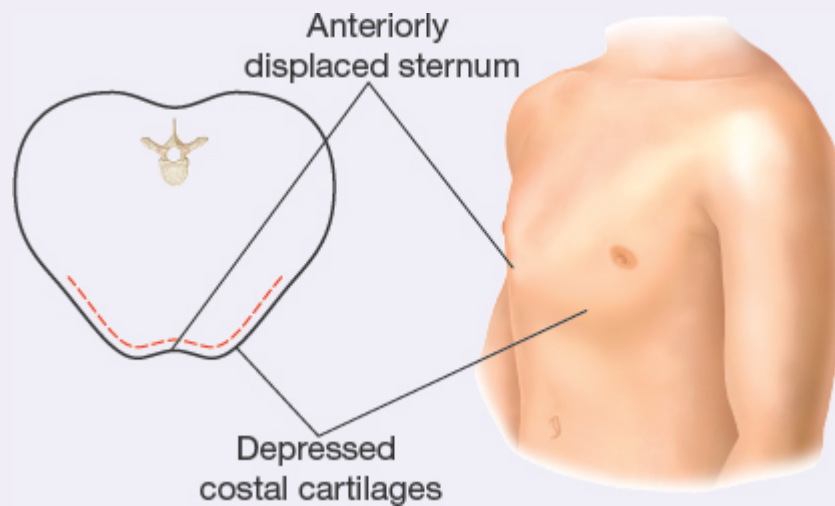

Pigeon Chest (*Pectus Carinatum*)

The sternum is displaced anteriorly, increasing the AP diameter. The costal cartilages adjacent to the protruding sternum are depressed.



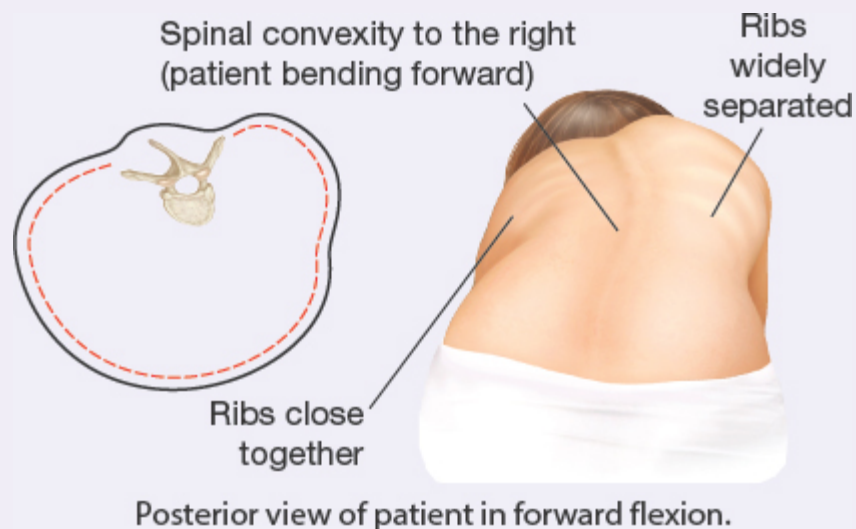

Posterior view of patient in forward flexion.

Thoracic Kyphoscoliosis

Abnormal spinal curvatures and vertebral rotation deform the chest. Distortion of the underlying lungs may make interpretation of lung findings very difficult.

Table 15-6. Normal and Altered Breath and Voice Sounds

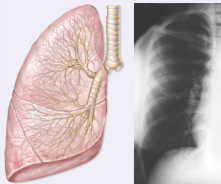
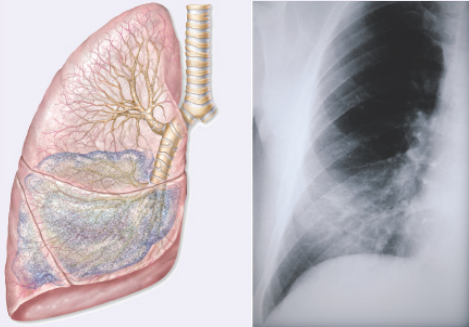
	Normal Air-Filled Lung	Consolidated Pneumonia)	Airless Lung (Lobar
			
Breath Sounds	Predominantly vesicular	Bronchial or bronchovesicular over the involved area	
Transmitted Voice Sounds	Spoken words muffled and indistinct Spoken “ee” heard as “ee” Whispered words faint and indistinct, if heard at all	Spoken “ee” heard as “ay” (<i>egophony</i>) Spoken words louder (<i>bronchophony</i>) Whispered words louder, clearer (<i>whispered pectoriloquy</i>)	
Tactile Fremitus	Normal NOTE: In the hyperinflated lung of COPD, breath sounds are decreased (muffled to distant) to absent, and transmitted voice sounds and fremitus are decreased.	Increased NOTE: In the dull lung of pleural effusion, breath sounds are decreased to absent (bronchial sounds possible at upper margin of effusion). Transmitted voice sounds are decreased to absent (but may be increased at upper margin of effusion). Fremitus is decreased.	

Table 15-7. Adventitious (Added) Lung Sounds: Causes and Qualities

Sound	Causes and Qualities
Crackles	<p>Crackles are discontinuous nonmusical sounds that can be early inspiratory (as in <i>COPD</i>), late inspiratory (as in <i>pulmonary fibrosis</i>), or biphasic (as in <i>pneumonia</i>). They are currently considered to result from a series of tiny explosions when small distal airways, deflated during expiration, pop open during inspiration. With few exceptions, recent acoustic studies indicate that the role of secretions as a cause of crackles is less likely.^{30,34}</p> <p>Fine crackles are softer, higher pitched, and more frequent per breath than coarse crackles. They are heard from <i>mid to late inspiration</i>, especially in the dependent areas of the lung, and change according to body position. They have a shorter duration and higher frequency than coarse crackles. Fine crackles appear to be generated by the “sudden inspiratory opening of small airways held closed by surface forces during the previous expiration.”³⁰</p> <p>Examples include <i>pulmonary fibrosis</i> (known for “Velcro rales”) and interstitial lung diseases such as <i>interstitial fibrosis</i> and <i>interstitial pneumonitis</i>.</p> <p>Coarse crackles appear in early inspiration and last throughout expiration (<i>biphasic</i>), have a popping sound, are heard over any lung region, and do not vary with body position. They have a longer duration and lower frequency than fine crackles, change or disappear with coughing, and are transmitted to the mouth. Coarse crackles appear to result from “boluses of gas passing through airways as they open and close intermittently.”³⁰</p> <p>Examples include <i>COPD</i>, <i>asthma</i>, <i>bronchiectasis</i>, <i>pneumonia</i> (crackles may become finer and change from mid to late inspiratory during recovery), and <i>heart failure</i>.</p>
Wheezes and Rhonchi	<p>Wheezes are continuous musical sounds that occur during rapid airflow when bronchial airways are narrowed almost to the point of closure. Wheezes can be inspiratory, expiratory, or biphasic. They may be localized, due to a foreign body, mucous plug, or tumor, or heard throughout the lung. Although wheezes are typical of asthma, they can occur in a number of pulmonary diseases. Recent studies suggest that as the airways become more narrowed, wheezes become less audible, culminating finally in “the silent chest” of severe asthma requiring immediate intervention.</p> <p>Rhonchi are considered by some to be a variant of wheezes, arising from the same mechanism, but lower in pitch. Unlike wheezes, rhonchi may disappear with coughing, so secretions may be involved.³⁰</p>
Stridor	<p>Stridor is a continuous, high-frequency, high-pitched musical sound produced during airflow through a narrowing in the upper respiratory tract. Stridor is best heard over the neck during inspiration but can be biphasic. Causes of the underlying airway obstruction include tracheal stenosis from intubation, airway edema after device removal, epiglottitis, foreign body, and anaphylaxis. Immediate intervention is warranted.</p>

Pleural Rub

A **pleural rub** is a discontinuous, low-frequency, grating sound that arises from inflammation and roughening of the visceral pleura as it slides against the parietal pleura. This nonmusical sound is biphasic, heard during inspiration and expiration, and often best heard in the axilla and base of the lungs.

Mediastinal Crunch (Hamman Sign)

A **mediastinal crunch** is a series of precordial crackles synchronous with the heartbeat, not with respiration. Best heard in the left lateral position, it arises from air entry into the mediastinum causing mediastinal emphysema (*pneumomediastinum*). It usually produces severe central chest pain and may be spontaneous. It has been reported in cases of tracheobronchial injury, blunt trauma, pulmonary disease, use of recreational drugs, childbirth, and rapid ascent from scuba diving.³⁰

Sources: Bohadana A et al. *N Engl J Med.* 2014;370:744; McGee S. *Evidence-Based Physical Diagnosis.* 3rd ed. Saunders; 2012; Loudon R, Murphy LH. *Am Rev Respir Dis.* 1994;130:663.

Table 15-8. Physical Findings in Selected Chest Disorders

The red boxes in this table provide a framework for the clinical assessment of common chest disorders. Start with the three boxes under percussion. Note resonant, dull, and hyperresonant. Then move from each of these to other boxes that emphasize some of the key differences among various conditions. The changes described vary with the extent and severity of the disorder. Abnormalities deep in the chest usually produce fewer signs than superficial ones and may cause no signs at all. Use the table for the direction of typical changes, not for absolute distinctions.

Condition	Percussion Note	Trachea	Breath Sounds	Adventitious Sounds	Tactile Fremitus and Transmitted Voice Sounds
Normal The tracheobronchial tree and alveoli are open; pleurae are thin and close together; mobility of the chest wall is unimpaired.	Resonant	Midline	Vesicular, except perhaps bronchovesicular and bronchial sounds over the large bronchi and trachea, respectively	None, except a few transient inspiratory crackles at the bases of the lungs	Normal
Left-Sided Heart Failure Increased pressure in the pulmonary veins causes congestion and interstitial edema (around the alveoli); bronchial mucosa may become edematous.	Resonant	Midline	Vesicular (normal)	Late inspiratory crackles in the dependent portions of the lungs; possibly wheezes	Normal
Chronic Bronchitis The bronchi are chronically inflamed, and a productive cough is present. Airway obstruction may develop.	Resonant	Midline	Vesicular (normal)	None; possible scattered coarse crackles in early inspiration and expiration; possible wheezes or rhonchi	Normal
Lobar Pneumonia (Consolidation) Alveoli fill with fluid, as in pneumonia	Dull over the airless area	Midline	Bronchial over the involved area	Late inspiratory crackles over the involved area	Increased over the involved area, with egophony, bronchophony, and whispered pectoriloquy
Partial Lobar Obstruction (Atelectasis) When a plug (from mucus or a foreign object) obstructs bronchial air flow, affected alveoli collapse and become airless.	Dull over the airless area	May be shifted toward involved side	Usually absent when bronchial plug persists. Exceptions include right upper lobe atelectasis, where adjacent tracheal sounds may be transmitted.	None	Usually absent when the bronchial plug persists. In right upper lobe atelectasis may be increased.

Pleural Effusion Fluid accumulates in the pleural space and separates air-filled lung from the chest wall, blocking the transmission of breath sounds.	Dull to flat over the fluid	Shifted toward the unaffected side in a large effusion	Decreased to absent, but bronchial breath sounds may be heard near top of large effusion.	None, except a possible pleural rub	Decreased to absent, but may be increased toward the top of a large effusion
Pneumothorax When air leaks into the pleural space, usually unilaterally, the lung recoils away from the chest wall. Pleural air blocks transmission of sound.	Hyperresonant or tympanic over the pleural air	Shifted toward the unaffected side if tension pneumothorax	Decreased to absent over the pleural air	None, except a possible pleural rub	Decreased to absent over the pleural air
Chronic Obstructive Pulmonary Disease (COPD) Slowly progressive disorder in which the distal air spaces enlarge and lungs become hyperinflated. Chronic bronchitis may precede or follow the development of COPD.	Diffusely hyperresonant	Midline	Decreased to absent, with delayed expiration	None, or the crackles, wheezes, and rhonchi of associated chronic bronchitis	Decreased
Asthma Widespread, usually reversible, airflow obstruction with bronchial hyperresponsiveness and underlying inflammation. During attacks, as air flow decreases lungs hyperinflate.	Resonant to diffusely hyperresonant	Midline	Often obscured by wheezes	Wheezes, possibly crackles	Decreased

REFERENCES

1. Parshall MB, Schwartzstein RM, Adams L, et al; American Thoracic Society Committee on Dyspnea. An official American Thoracic Society statement: update on the mechanisms, assessment, and management of dyspnea. *Am J Respir Crit Care Med*. 2012;185(4):435–452.
2. Vogelmeier CF, Criner GJ, Martinez FJ, et al. Global initiative for chronic obstructive lung disease. Global strategy for the diagnosis, management, and prevention of chronic obstructive lung disease 2017 report. GOLD executive summary. *Am J Respir Crit Care Med*. 2017;195(5):557–582.
3. Celli BR, Cote CG, Marin JM, et al. The body-mass index, airflow obstruction, dyspnea, and exercise capacity index in chronic obstructive pulmonary disease. *N Engl J Med*. 2004;350(10):1005–1012.
4. Bestall JC, Paul EA, Garrod R, et al. Usefulness of the Medical Research Council (MRC) dyspnoea scale as a measure of disability in patients with chronic obstructive pulmonary disease. *Thorax*. 1999;54(7):581–586.
5. Kerlin MP. In the clinic. Asthma. *Ann Intern Med*. 2014;160(5):ITC3–1.
6. Smith JA, Woodcock A. Chronic cough. *N Engl J Med*. 2016;375(16):1544–1551.

7. Canning BJ, Chang AB, Bolser DC, et al. Anatomy and neurophysiology of cough: CHEST Guideline and Expert Panel report. *Chest*. 2014;146(6):1633–1648.
8. Musher DM, Thorner AR. Community acquired pneumonia. *N Engl J Med*. 2014;371(17):1619–1628.
9. Wunderink RG, Waterer GW. Clinical practice. Community-acquired pneumonia. *N Engl J Med*. 2014;370(6):543–551.
10. Bel EH. Clinical practice. Mild asthma. *N Engl J Med*. 2013;369(6):549–557.
11. Braman SS. Chronic cough due to acute bronchitis: ACCP evidence-based clinical practice guidelines. *Chest*. 2006;129(1 Suppl):95S–103S.
12. Novosad SA, Barker AF. Chronic obstructive pulmonary disease and bronchiectasis. *Curr Opin Pulm Med*. 2013;19(2):133–139.
13. Moulton BC, Barker AF. Pathogenesis of bronchiectasis. *Clin Chest Med*. 2012;33(2):211–217.
14. Lara AR, Schwarz MI. Diffuse alveolar hemorrhage. *Chest*. 2010;137(5):1164–1171.
15. Huffman JC, Pollack MH, Stern TA. Panic disorder and chest pain: mechanisms, morbidity, and management. *Prim Care Companion J Clin Psychiatry*. 2002;4(2):54–62.
16. Demiryoguran NS, Karcioğlu O, Topacoglu H, et al. Anxiety disorder in patients with non-specific chest pain in the emergency setting. *Emerg Med J*. 2006;23(2):99–102.
17. Katerndahl DA. Chest pain and its importance in patients with panic disorder: an updated literature review. *Prim Care Companion J Clin Psychiatry*. 2008;10(5):376–383.
18. McConaghy JR, Oza RS. Outpatient diagnosis of acute chest pain in adults. *Am Fam Physician*. 2013;87(3):177–182.
19. Jordan AS, McSharry DG, Malhotra A. Adult obstructive sleep apnoea. *Lancet*. 2014;383(9918):736–747.
20. Balanchandran JS, Patel SR. In the clinic: obstructive sleep apnea. *Ann Intern Med*. 2014;161(9):ITC1–15.
21. McGee S. [Chapter 26](#): Inspection of the chest. In: *Evidence-Based Physical Diagnosis*. 3rd ed. Philadelphia, PA: Saunders; 2012:233–234.
22. McGee S. [Chapter 27](#): Palpation and percussion of the chest. In: *Evidence-Based Physical Diagnosis*. 3rd ed. Philadelphia, PA: Saunders; 2012:240.
23. Wong CL, Holroyd-Leduc J, Straus SE. Does this patient have a pleural effusion? *JAMA*. 2009;301(3):309–317.
24. McGee S. [Chapter 27](#): Palpation and percussion of the chest. In: *Evidence-Based Physical Diagnosis*. 3rd ed. Philadelphia, PA: Saunders; 2012:248.
25. Loudon R, Murphy LH. Lungs sounds. *Am Rev Respir Dis*. 1994;130(4):663–673.
26. Epler GR, Carrington CB, Gaensler EA. Crackles (rales) in the interstitial pulmonary diseases. *Chest*. 1978;73(3):333–339.
27. Nath AR, Capel LH. Inspiratory crackles and mechanical events of breathing. *Thorax*. 1974;29(6):695–698.
28. Nath AR, Capel LH. Lung crackles in bronchiectasis. *Thorax*. 1980;35(9):694–699.

29. Littner M. In the clinic: chronic obstructive pulmonary disease. *Ann Intern Med.* 2011;154(7):ITC4–1.
30. Bohadana A, Izbicki G, Kraman SS. Fundamentals of lung auscultation. *N Engl J Med.* 2014;370(8):744–751.
31. Niewoehner DE. Clinical practice. Outpatient management of severe COPD. *N Engl J Med.* 2010;362(15):1407–1416.
32. Qaseem A, Wilt TJ, Weinberger SE, et al; American College of Physicians; American College of Chest Physicians; American Thoracic Society; European Respiratory Society. Diagnosis and management of stable chronic obstructive pulmonary disease: a clinical practice guideline update from the American College of Physicians, American College of Chest Physicians, American Thoracic Society, and European Respiratory Society. *Ann Intern Med.* 2011;155(3):179–191.
33. Spruit MA, Singh SJ, Garvey C, et al; ATS/ERS Task Force on Pulmonary Rehabilitation. An official American Thoracic Society/European Respiratory Society statement: key concepts and advances in pulmonary rehabilitation. *Am J Respir Crit Care Med.* 2013;188(8):e13–e64.
34. McGee S. Chapter 30: Pneumonia. In: *Evidence-Based Physical Diagnosis*. 3rd ed. Philadelphia, PA: Saunders; 2012:272.
35. Siegel RL, Miller KD, Jemal A. Cancer statistics, 2018. *CA Cancer J Clin.* 2018;68(1):7–30.
36. Howlader N, Noone AM, Krapcho M, et al. SEER Cancer Statistics Review, 1975–2014. 2017. Available at https://seer.cancer.gov/csr/1975_2014/. Accessed April 18, 2018.
37. Jamal A, Phillips E, Gentzke AS, et al. Current cigarette smoking among adults—United States, 2016. *MMWR Morb Mortal Wkly Rep.* 2018;67(2):53–59.
38. Centers for Disease Control and Prevention. What are the risk factors for lung cancer? Available at https://www.cdc.gov/cancer/lung/basic_info/risk_factors.htm. Accessed April 18, 2018.
39. Manser R, Lethaby A, Irving LB, et al. Screening for lung cancer. *Cochrane Database Syst Rev.* 2013;(6):CD001991.
40. National Lung Screening Trial Research Team, Aberle DR, Adams AM, et al. Reduced lung-cancer mortality with low-dose computed tomographic screening. *N Engl J Med.* 2011;365(5):395–409.
41. Moyer VA; U.S. Preventive Services Task Force. Screening for lung cancer: U.S. Preventive Services Task Force recommendation statement. *Ann Intern Med.* 2014;160(5):330–338.
42. Wender R, Fontham ET, Barrera E Jr, et al. American Cancer Society lung cancer screening guidelines. *CA Cancer J Clin.* 2013;63(2):107–117.
43. Kahwati LC, Feltner C, Halpern M, et al. Primary care screening and treatment for latent tuberculosis infection in adults: evidence report and systematic review for the U.S. Preventive Services Task Force. *JAMA.* 2016;316(9):970–983.
44. U.S. Preventive Services Task Force, Bibbins-Domingo K, Grossman DC, et al. Screening for Latent Tuberculosis Infection in Adults: U.S. Preventive Services Task Force Recommendation Statement. *JAMA.* 2016;316(9):962–969.
45. Jonas DE, Amick HR, Feltner C, et al. Screening for obstructive sleep apnea in adults: evidence report and systematic review for the U.S. Preventive Services Task Force. *JAMA.* 2017;317(4):415–433.
46. Johns MW. A new method for measuring daytime sleepiness: the Epworth sleepiness scale. *Sleep.* 1991;14(6):540–545.

47. Kapur VK, Auckley DH, Chowdhuri S, et al. Clinical practice guideline for diagnostic testing for adult obstructive sleep apnea: an American Academy of Sleep Medicine Clinical Practice Guideline. *J Clin Sleep Med*. 2017;13(3):479–504.
48. United States Preventive Services Task Force, Bibbins-Domingo K, Grossman DC, et al. Screening for obstructive sleep apnea in adults: U.S. Preventive Services Task Force Recommendation Statement. *JAMA*. 2017;317(4):407–414.
49. Qaseem A, Dallas P, Owens DK, et al. Diagnosis of obstructive sleep apnea in adults: a clinical practice guideline from the American College of Physicians. *Ann Intern Med*. 2014;161(3):210–220.
50. Epstein LJ, Kristo D, Strollo PJ Jr, et al. Clinical guideline for the evaluation, management and long-term care of obstructive sleep apnea in adults. *J Clin Sleep Med*. 2009;5(3):263–276.
51. Chung F, Subramanyam R, Liao P, et al. High STOP-Bang score indicates a high probability of obstructive sleep apnoea. *Br J Anaesth*. 2012;108(5):768–775.
52. Nagappa M, Liao P, Wong J, et al. Validation of the STOP-bang questionnaire as a screening tool for obstructive sleep apnea among different populations: a systematic review and meta-analysis. *PLoS One*. 2015;10(12):e0143697.

CHAPTER 16

Cardiovascular System

The Bates' suite offers these additional resources to enhance learning and facilitate understanding of this chapter:

- *Bates' Pocket Guide to Physical Examination and History Taking*, 9th edition
- *Bates' Visual Guide to Physical Examination* (Vol. 10: Cardiovascular System)
- thePoint online resources, for students and instructors:
<http://thepoint.lww.com>

ANATOMY AND PHYSIOLOGY

Combining your knowledge of anatomy and physiology with hands-on practice of inspection, palpation, and auscultation brings rewards of proven diagnostic value.

Surface Projections of the Heart and Great Vessels

The *mediastinum* is a connective tissue-lined compartment located centrally in the thoracic cavity. It is bordered by the lungs on either side, the sternum anteriorly, and the thoracic vertebral bodies posteriorly. The mediastinum houses the heart and its great vessels—the *aorta*, *pulmonary artery*, and *superior* and *inferior vena cavae*—as well the esophagus, trachea, thoracic duct, and thoracic lymph nodes.

Visualize the underlying structures of the heart and other mediastinal structures as you inspect the anterior chest. Note that the *right ventricle* (RV) is the most anterior structure of the heart. This chamber and the pulmonary

artery form a wedge-like structure behind and to the left of the sternum, outlined in Figure 16-1.

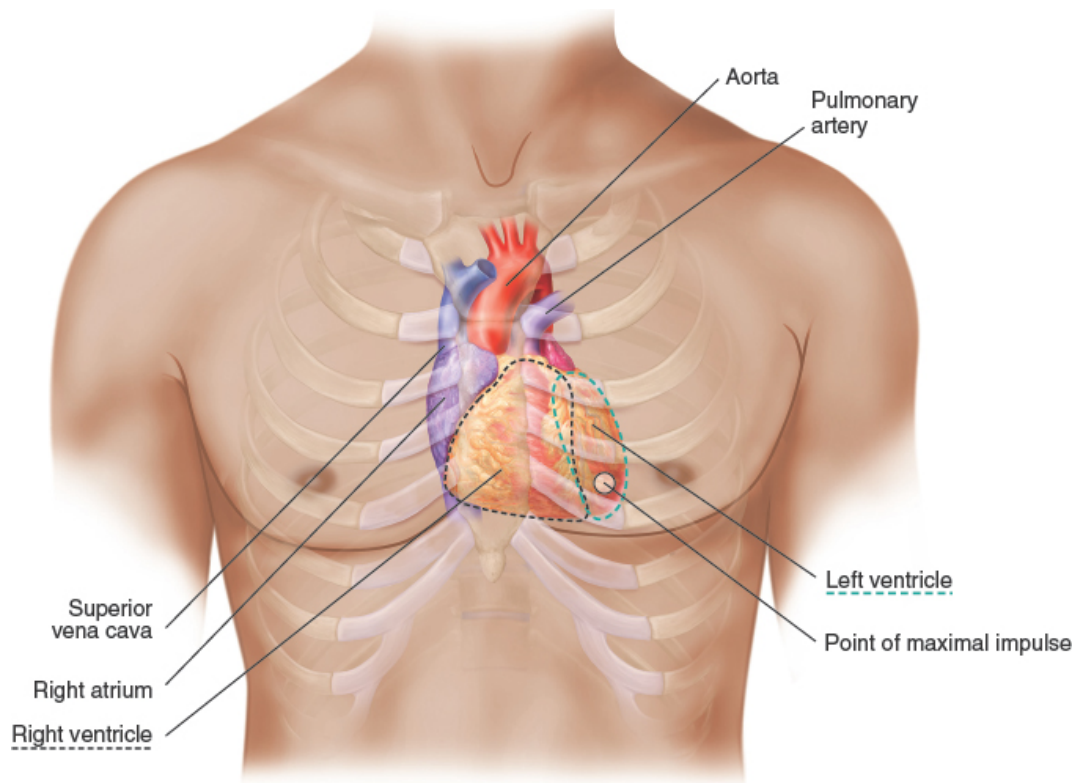

FIGURE 16-1. Major cardiac structures as visualized through the chest wall.

The inferior border of the RV lies below the junction of the sternum and the xiphoid process. The RV narrows superiorly and joins the pulmonary artery at the level of the sternal angle, or “base of the heart,” a clinical term that refers to the superior aspect of the heart at the valve plane, which is near the right and left second intercostal spaces adjacent to the sternum. This should be distinguished from the “apex of the heart,” which is located inferolaterally.

The *left ventricle* (LV), behind the RV and to the left, forms the left lateral margin of the heart (see Fig. 16-1). Its tapered inferior tip is often termed the *cardiac apex*. It is clinically important because it produces the apical impulse, identified during palpation of the precordium as the **point of maximal impulse (PMI)**. This impulse locates the left border of the heart and is normally found in the fifth intercostal space at or just medial to the left

midclavicular line (or 7 to 9 cm lateral to the midsternal line). In supine patients, the diameter of the PMI is approximately 1 to 2.5 cm. The PMI is not always palpable, even in a healthy patient with a normal heart. Detection is affected by both the patient's body habitus and position during the examination.

Rarely, in **dextrocardia**, the PMI is located on the right side of the chest.

A PMI >2.5 cm is evidence of left ventricular hypertrophy (LVH), often seen in hypertension or dilated cardiomyopathy.

In some patients, the most prominent precordial impulse may not be at the apex of the left ventricle. For example, in patients with chronic obstructive pulmonary disease (COPD), the most prominent palpable impulse or PMI may be in the xiphoid or epigastric area due to right ventricular hypertrophy.

Displacement of the PMI lateral to the midclavicular line or >10 cm lateral to the midsternal line occurs in LVH and also in ventricular dilatation from myocardial infarction (MI) or heart failure.

Above the heart lie the great vessels. The *pulmonary artery* bifurcates quickly into its left and right branches. The *aorta* curves upward from the left ventricle to the level of the sternal angle, where it arches posteriorly to the left and then downward. On the medial border, the *superior* and *inferior venae cavae* channel venous blood from the upper and lower portions of the body into the right atrium.

Also familiarize yourself with the appearance of the heart and great vessels in a chest radiograph (Figs. 16-2 and 16-3). Understanding the contours of these structures can help in describing the location of pathologic processes.

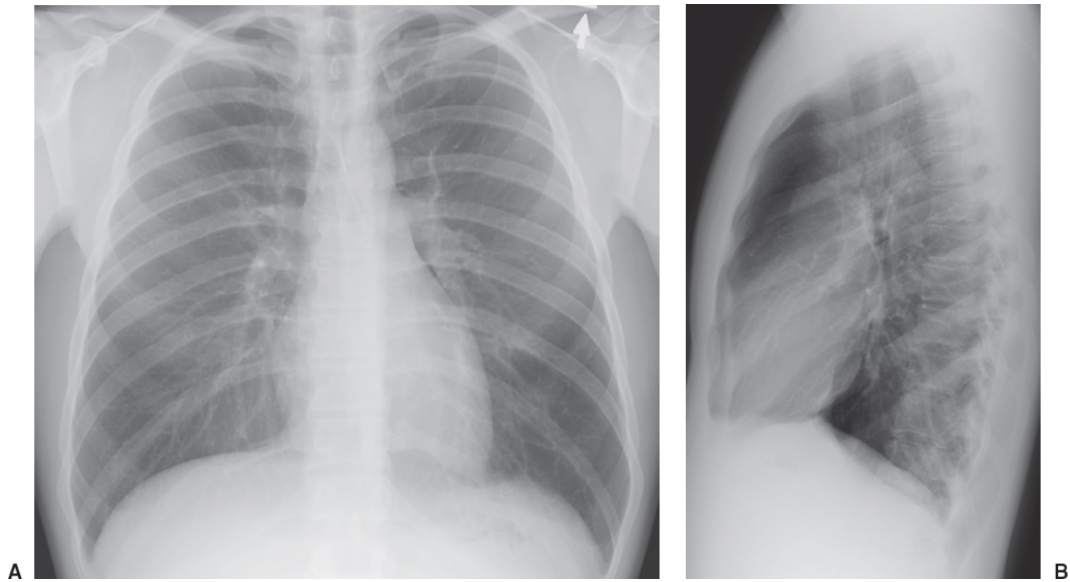

FIGURE 16-2. Normal posteroanterior (A) and lateral (B) chest radiographs. (From Collins J, Stern EJ. *Chest Radiology: The Essentials*. 3rd ed. Wolters Kluwer; 2015, Fig. 1-2ab.)

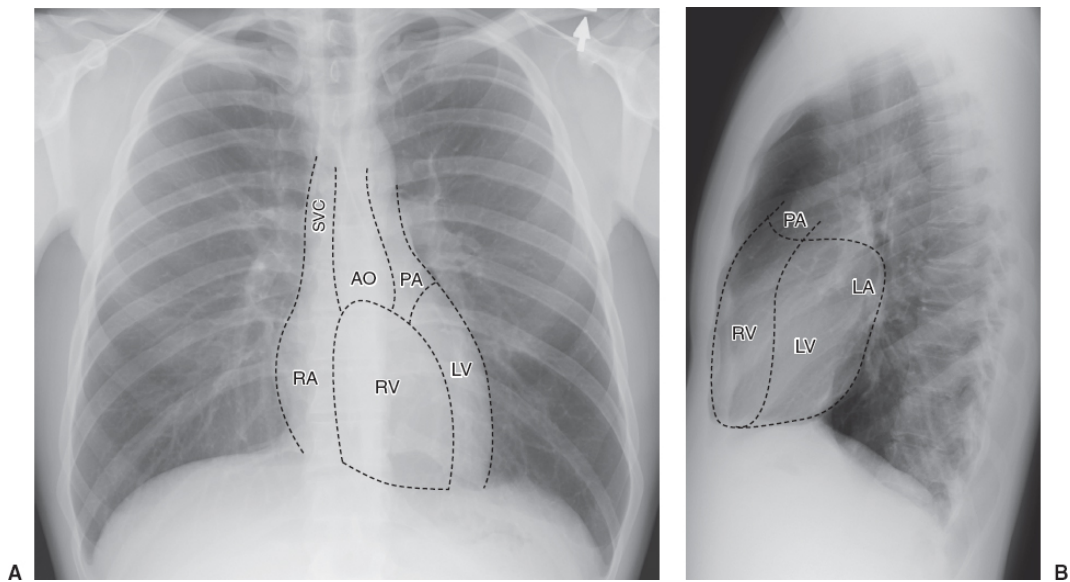

FIGURE 16-3. Normal posteroanterior (A) and lateral (B) chest radiographs with cardiac chambers and great vessels outlined. AO, aorta; LA, left atrium; LV, left ventricle; PA, pulmonary artery; RA, right atrium; RV, right ventricle; SVC, superior vena cava. (Modified from Collins J, Stern EJ. *Chest Radiology: The Essentials*. 3rd ed. Wolters Kluwer; 2015, Fig. 1-2ab.)

Cardiac Chambers, Valves, and Circulation

Circulation through the heart is diagrammed below. Identify the cardiac chambers, valves, and direction of blood flow. Because of their location, the *mitral* and *tricuspid* valves are often called *atrioventricular (AV) valves*. The *aortic* and *pulmonic* valves are called *semilunar valves* because the valve leaflets are shaped like half-moons.

In most adults, the diastolic sounds of S_3 and S_4 are pathologic, and are correlated with systolic and diastolic heart failure, respectively.^{1,2}

As the heart valves close, the heart sounds of S_1 and S_2 arise from vibrations emanating from the leaflets, the adjacent cardiac structures, and the flow of blood. Study carefully the opening and closing of the AV and semilunar valves in relation to events in the cardiac cycle to improve your diagnostic accuracy as you auscultate the heart. In [Figure 16-4](#), note that the aortic and pulmonic valves are closed, and the mitral and tricuspid valves are open, as seen in diastole.

An S_3 corresponds to an abrupt deceleration of inflow across the mitral valve.

An S_4 corresponds to increased left ventricular end diastolic stiffness which decreases compliance.

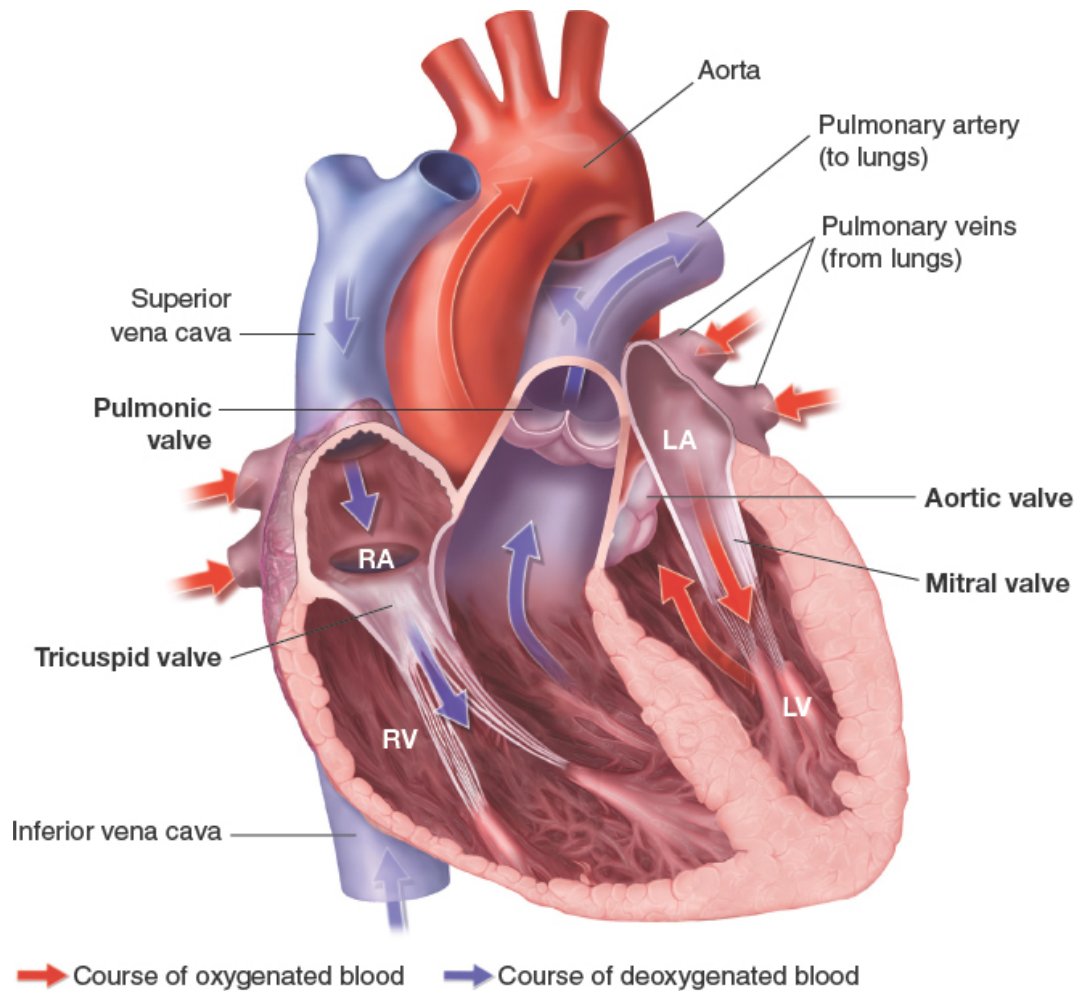

FIGURE 16-4. Cardiac chambers, valves, and circulation. RA, right atrium; LA, left atrium; RV, right ventricle; LV, left ventricle.

Events in the Cardiac Cycle

The *cardiac cycle* describes the complete movement of the heart and includes the period from the beginning of one heartbeat to the beginning of the next one. The heart serves as a pump that generates varying pressures as its chambers contract and relax throughout the cycle phases of systole and diastole (Fig. 16-5). *Systole* is the period of ventricular contraction when the left ventricle ejects blood into the aorta. After the ventricle ejects much of its blood into the aorta, the pressure levels off and starts to fall. Ventricular pressure falls further, and blood flows from atrium to ventricle. This period of ventricular relaxation is called *diastole*. Late in diastole, ventricular pressure rises slightly during inflow of blood from atrial contraction.

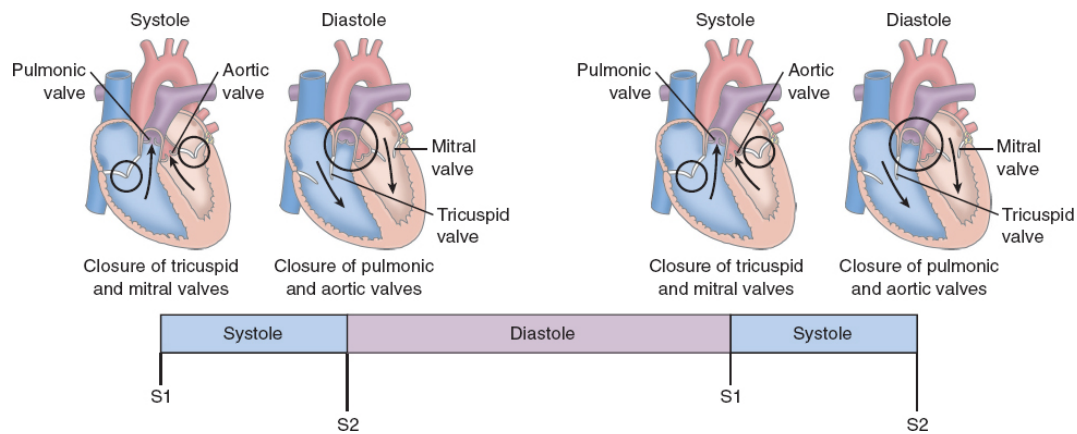

FIGURE 16-5. Cardiac cycle, direction of blood flow. (Modified from Jensen S. *Nursing Health Assessment: A Best Practice Approach*. 3rd ed. Wolters Kluwer; 2019, [Fig. 17-8.](#))

Note that during *systole* the aortic valve is open, allowing ejection of blood from the LV into the aorta. The mitral valve is closed, preventing blood from regurgitating back into the left atrium. In contrast, during *diastole* the aortic valve is closed, preventing regurgitation of blood from the aorta back into the LV. The mitral valve is open, allowing blood to flow from the left atrium into the relaxed LV. At the same time, during systole, the pulmonic valve opens, and the tricuspid valve closes as blood is ejected from the RV into the pulmonary artery. During diastole, the pulmonic valve closes, and the tricuspid valve opens as blood flows into the relaxed right ventricle.

Understanding the interrelationships of the pressure gradients in the left heart (the left atrium, left ventricle, and aorta), together with the position and movement of the four heart valves, is fundamental to understanding heart sounds. An extensive literature explores how heart sounds are generated. Possible explanations include closure of the valve leaflets; tensing of related structures, leaflet positions, and pressure gradients at the time of atrial and ventricular systole; and the acoustic effects of moving columns of blood.

Trace the changing left ventricular pressures and sounds through one cardiac cycle. Note that S₁ and S₂ define the duration of systole and diastole. The explanations given here are oversimplified and focused on left-sided cardiac pressures but retain clinical usefulness to understanding the cycle.

During diastole, pressure in the blood-filled left atrium slightly exceeds that in the relaxed LV, and blood flows from left atrium to left ventricle across the open mitral valve (Fig. 16-6). Just before the onset of systole, atrial contraction produces a slight pressure rise in both chambers.

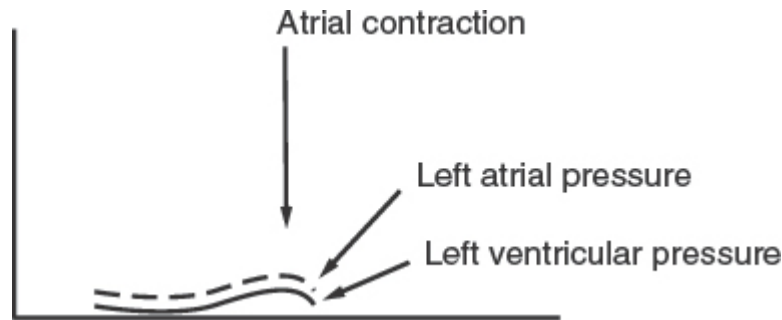

FIGURE 16-6. Diastole—atrial contraction.

During systole, the LV starts to contract, and ventricular pressure rapidly exceeds left atrial pressure, closing the mitral valve (Fig. 16-7). Closure of the mitral valve and the tricuspid valve in the right side of the heart produce the first heart sound, S_1 .

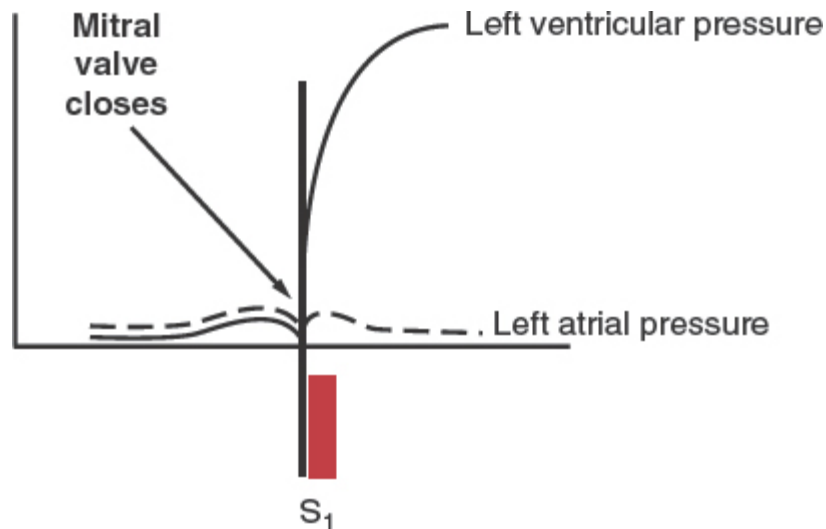

FIGURE 16-7. Diastole—mitral valve closes.

As left ventricular pressure continues to rise, it quickly exceeds the pressure in the aorta and forces the aortic valve open (Fig. 16-8).

In some pathologic conditions, an early systolic ejection sound (E_j) accompanies the opening of the aortic valves (see Fig. 16-8).

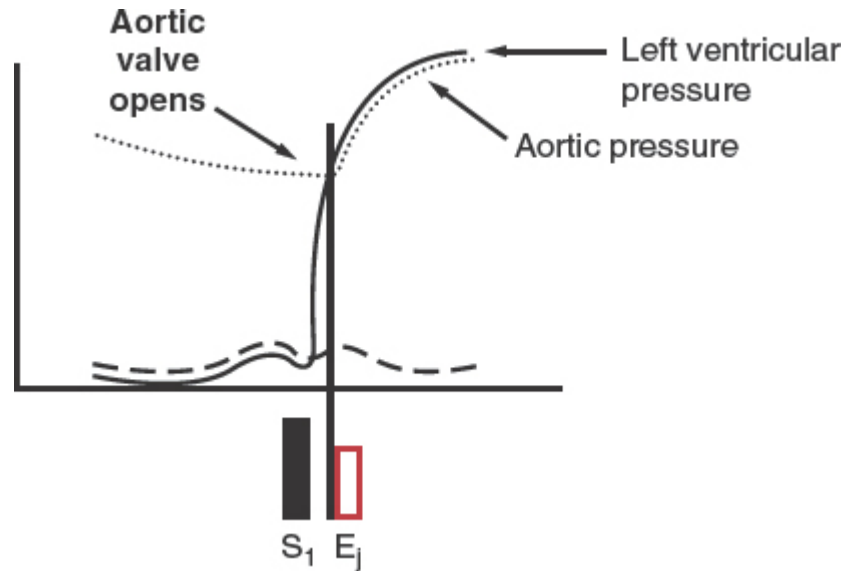

FIGURE 16-8. Systole—aortic valve opens.

Normally, maximal left ventricular pressure corresponds to systolic blood pressure. As the LV ejects most of its blood, ventricular pressure begins to fall. When left ventricular pressure drops below aortic pressure, the aortic valve closes (Fig. 16-9). Aortic valve closure, as well as the closure of the pulmonic valves, produces the second heart sound, S_2 , and another diastole begins.

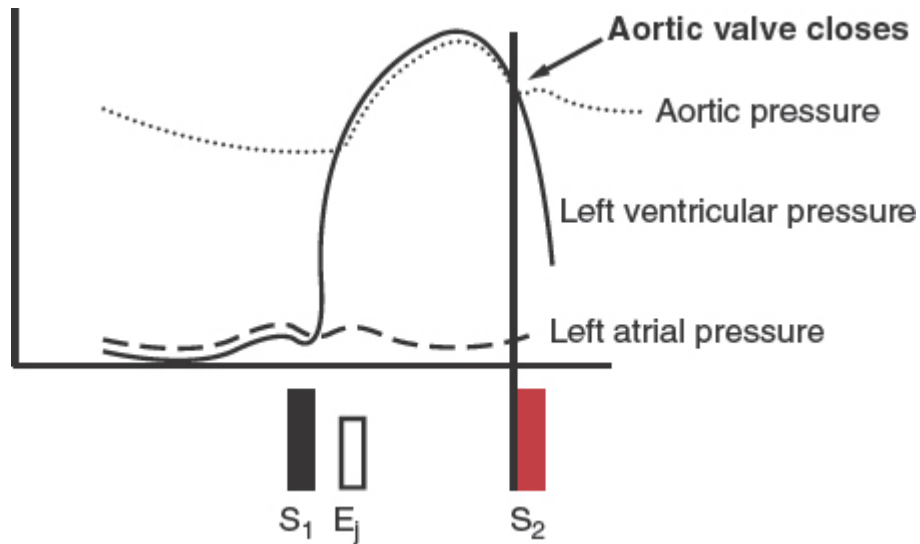

FIGURE 16-9. Systole—aortic valve closes.

In diastole, left ventricular pressure continues to drop and falls below left atrial pressure. The mitral valve opens (Fig. 16-10). This event is usually silent.

The opening of the mitral valve may be audible as a pathologic opening snap (OS) if valve leaflet motion is restricted, as in mitral stenosis (see Fig. 16-10).

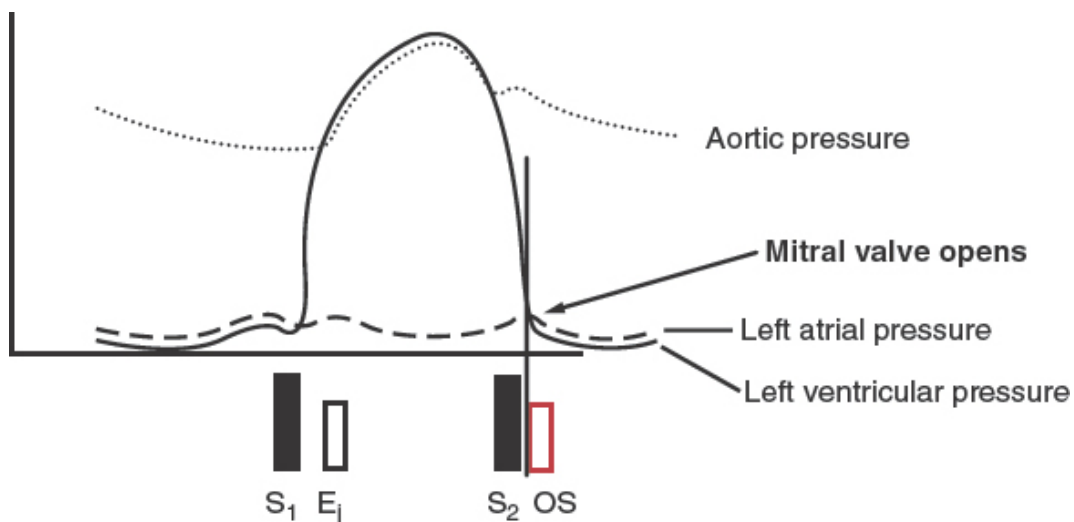

FIGURE 16-10. Diastole—mitral valve opens.

After the mitral valve opens, there is a period of rapid ventricular filling as blood flows early in diastole from left atrium to LV (Fig. 16-11).

In children and young adults, a third heart sound, S_3 , may arise from rapid deceleration of the column of blood against the ventricular wall (see Fig. 16-11).

In older adults, an S_3 , sometimes termed “an S_3 gallop,” usually indicates pathology.

Although not often heard in normal adults, a fourth heart sound, S_4 , marks atrial contraction (Fig. 16-12). It immediately precedes S_1 of the next beat and can also reflect a pathologic ventricular stiffness, as seen in hypertension or an acute myocardial infarction.

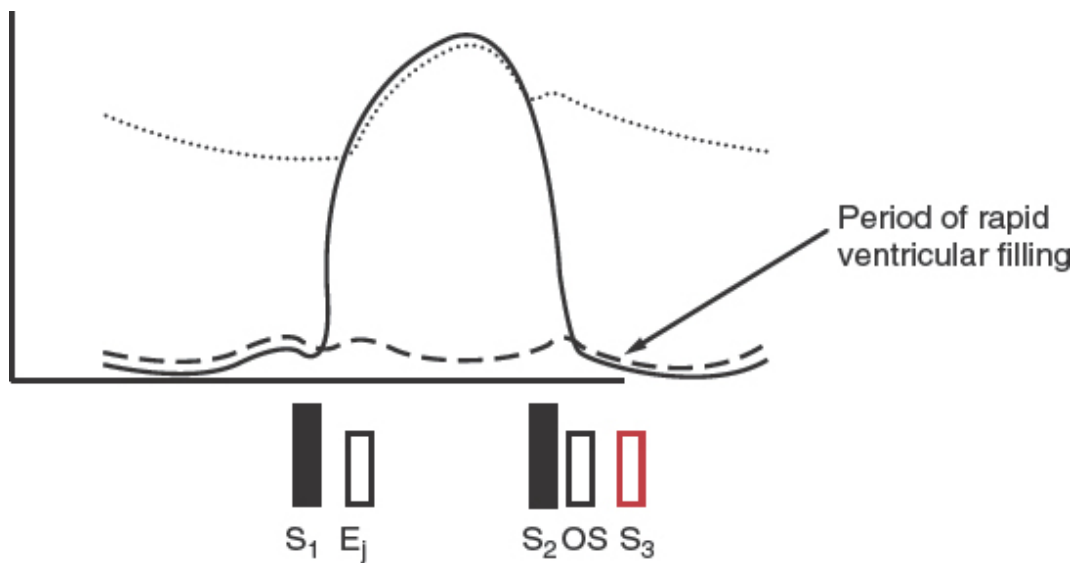

FIGURE 16-11. Diastole—rapid ventricular filling; S_3 .

Splitting of Heart Sounds

While these events are occurring on the left side of the heart, similar changes are occurring on the right side, which involves the right atrium, tricuspid valve, RV, pulmonic valve, and pulmonary arteries. Right ventricular and pulmonary arterial pressures are significantly lower than corresponding pressures on the left side. **Note that right-sided cardiac events usually occur slightly later than those on the left.**

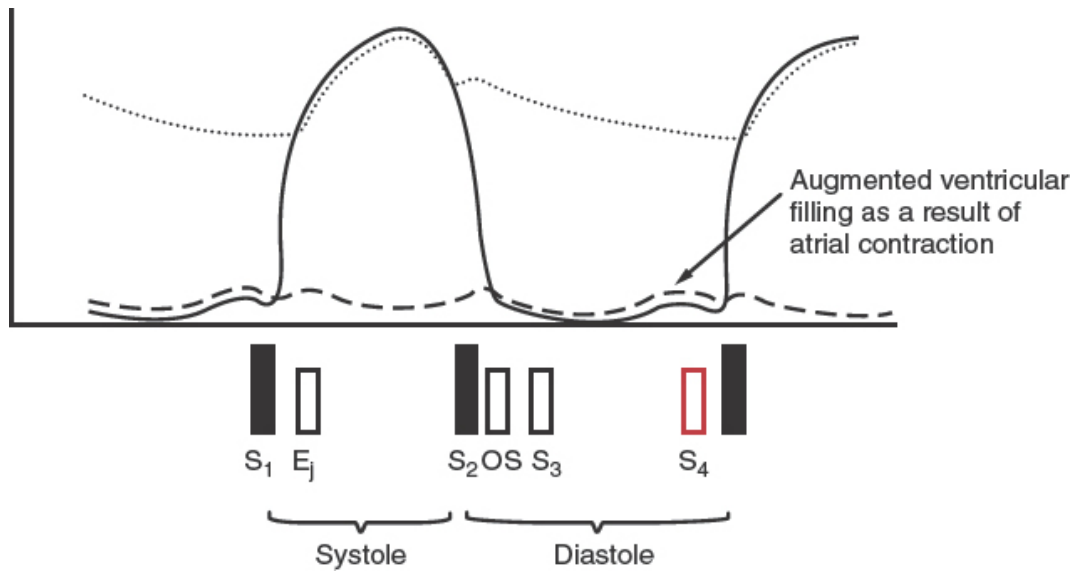

FIGURE 16-12. Diastole—atrial contraction; S_4 .

The second heart sound, S_2 , and its two components, A_2 and P_2 , are caused primarily by closure of the aortic and pulmonic valves, respectively. During inspiration, the right heart filling time is increased, which increases right ventricular stroke volume and the duration of right ventricular ejection compared with the neighboring LV. This delays the closure of the pulmonic valve, P_2 , splitting S_2 into its two audible components. During expiration, the right ventricular ejection period is faster, and A_2 and P_2 fuse into a single sound, S_2 (Fig. 16-13). Note that because the walls of veins contain less smooth muscle, the venous system has more capacitance than the arterial system and lower systemic pressure. Distensibility and impedance in the pulmonary vascular bed contribute to the “hangout time” that delays P_2 .³

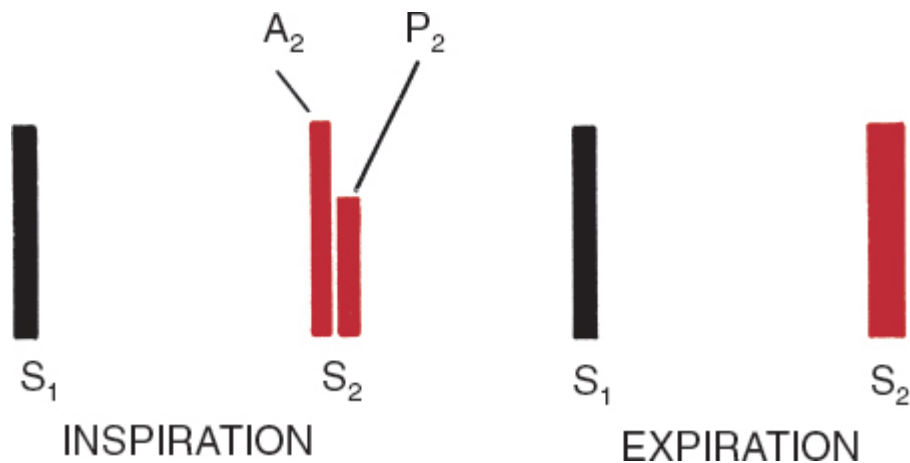

FIGURE 16-13. Splitting of S_2 during inspiration.

Of the two components of the S_2 , A_2 is normally louder, reflecting the high pressure in the aorta. It is heard throughout the precordium. In contrast, P_2 is relatively soft, reflecting the lower pressure in the pulmonary artery and as such is best auscultated near its anatomic location, the second and third left intercostal spaces close to the sternum. It is here that you should search for the splitting of S_2 .

S_1 also has two components, an earlier mitral and a later tricuspid sound. The mitral sound can be heard throughout the precordium and is loudest at the cardiac apex. The softer tricuspid component is heard best at the lower left sternal border; it is here that you may hear a split S_1 , which is a normal finding. The earlier louder mitral component may mask the tricuspid sound, however, and splitting is not always detectable. Splitting of S_1 does not vary with respiration.

Heart Murmurs

Heart murmurs are distinct heart sounds distinguished by their pitch and their longer duration. They are attributed to turbulent blood flow and usually indicate valvular heart disease. At times, they may also represent “innocent” flow murmurs, especially in young adults. A *stenotic* valve has an abnormally narrowed orifice that obstructs blood flow, as in aortic stenosis, and causes a characteristic murmur. Valves can also close abnormally,

resulting in *regurgitation*. Such a valve allows blood to leak backward in a retrograde direction and produces a regurgitant murmur.

To identify murmurs accurately, you must learn where they are best heard on the chest wall, their timing in systole or diastole, and their descriptive qualities. In the Techniques of Examination section, you will learn to integrate location and timing with the murmur’s shape, maximal intensity, direction of radiation, grade of intensity, pitch, and quality (see pp. 523–527).

Relation of Auscultatory Findings to the Chest Wall

The locations on the chest wall where you auscultate heart sounds and murmurs help identify the valve or chamber where they originate ([Box 16-1](#)).

Box 16-1. Chest Wall Location and Origin of Valve Sounds and Murmurs

Chest Wall Location	Typical Origin of Sounds and Murmurs
Right second intercostal space or cardiac apex	Aortic valve
Left second and third intercostal spaces close to the sternum, but also at higher or lower levels	Pulmonic valve
At or near the lower left sternal border	Tricuspid valve
At and around the cardiac apex	Mitral valve

These areas overlap, as illustrated in [Figure 16-14](#). Integrating the auscultatory location with the timing of the sound or murmur, either systole or diastole, is an important first step in identifying sounds and murmurs correctly, and often leads to accurate bedside diagnosis when integrated with other cardiac findings.

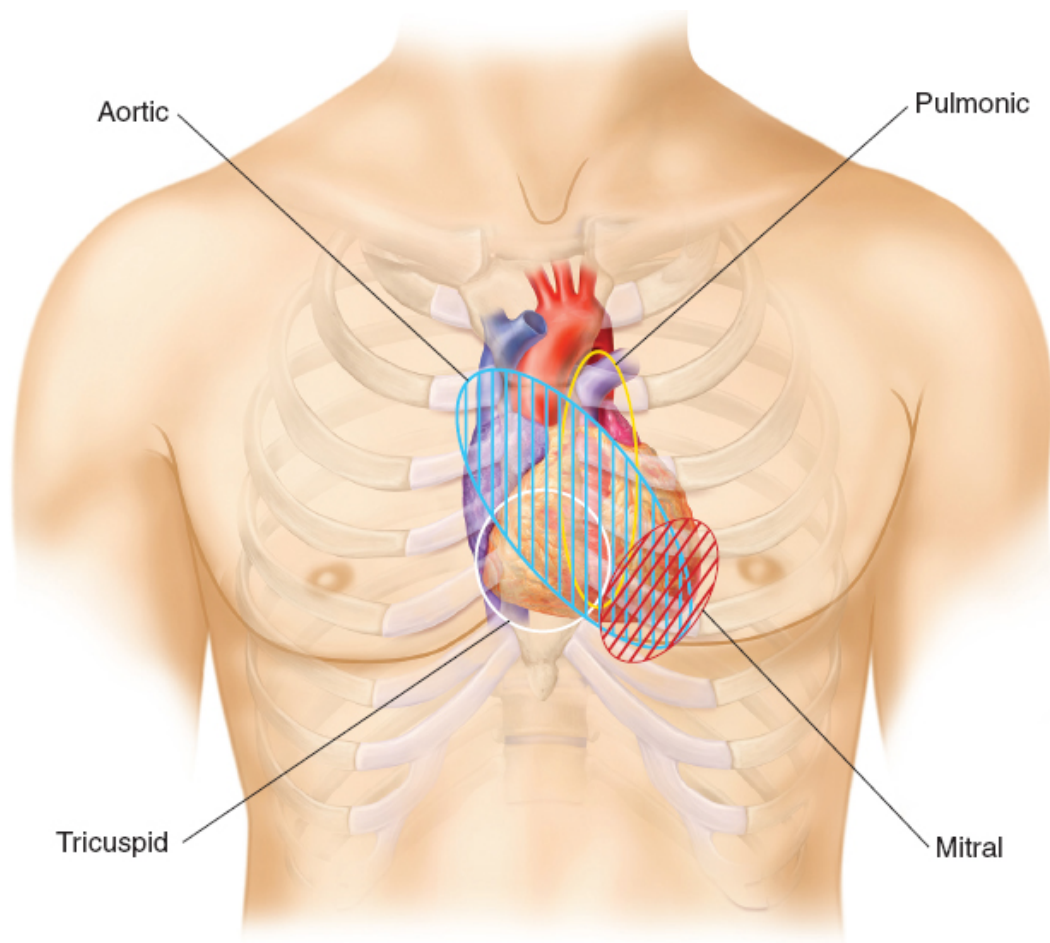

FIGURE 16-14. Precordial areas of cardiac auscultation.

Conduction System

An electrical conduction system stimulates and coordinates the contraction of cardiac muscle.

Normally, each electrical impulse originates in the *sinus node*, a group of specialized cardiac cells located in the right atrium near the junction of the vena cava. The sinus node acts as the cardiac pacemaker and automatically discharges an impulse anywhere from *60 to 100 times a minute*. This impulse travels through both atria to the *AV node*, a specialized group of cells located low in the atrial septum. Here, the impulse is delayed before passing down the *bundle of His* and its branches to the ventricular myocardium. Muscular contraction follows: first the atria, then the ventricles. The normal conduction system is diagrammed in [Figure 16-15](#) in simplified

form. The *electrocardiogram*, or *ECG (EKG)*, records these events. Contraction of cardiac smooth muscle produces electrical activity, resulting in a series of waves on the ECG. You will need further instruction and considerable practice to interpret recordings from patients.

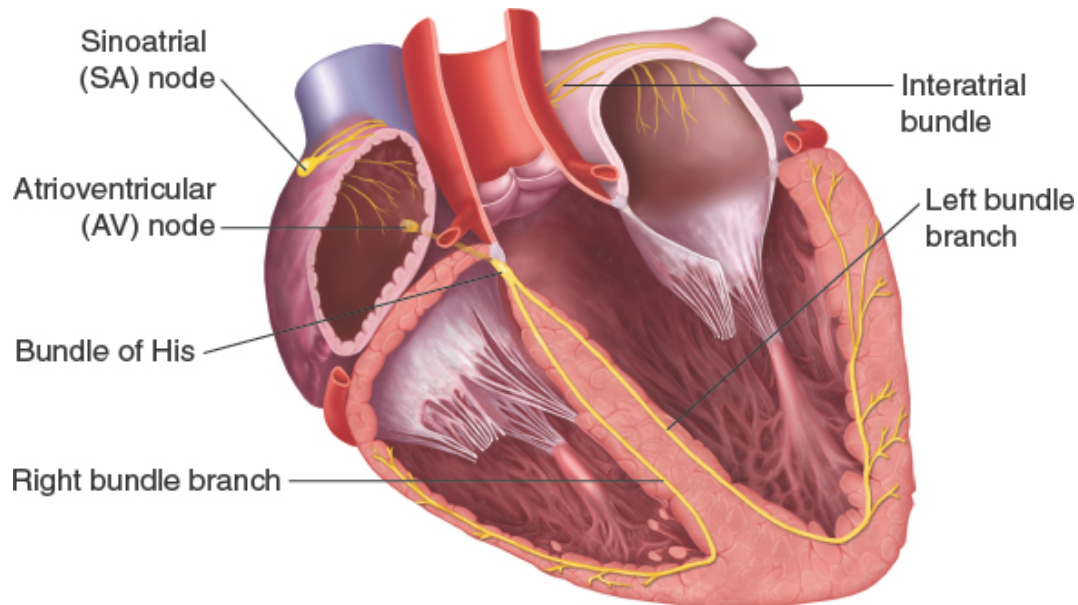

FIGURE 16-15. Cardiac conduction system.

The Heart as a Pump

The left and right ventricles pump blood into the systemic and pulmonary arterial trees, respectively. *Cardiac output*, the volume of blood ejected from each ventricle in 1 minute, is the product of heart rate and stroke volume. *Stroke volume* is the volume of blood ejected with each heartbeat, and it is dependent on preload, myocardial contractility, and afterload. The *ejection fraction (EF)* is the percentage of ventricular volume ejected during each heartbeat and is normally 60%.

Heart failure has two common manifestations, and the classification is determined by the EF. The terms *heart failure with preserved EF* and *heart failure with reduced EF* are two distinct clinical entities with different treatment algorithms.⁴

- *Preload* refers to the load that stretches the cardiac muscle before contraction. The volume of blood in the RV at the end of diastole

constitutes its preload for the next beat. Right ventricular preload is increased by increasing venous return to the right heart. Physiologic causes include inspiration and the increased volume of blood flow from exercising muscles. The increased blood volume of a dilated RV in heart failure also increases preload.

Causes of decreased right ventricular preload include exhalation, dehydration, and pooling of blood in the capillary bed or the venous system.

- *Myocardial contractility* refers to the ability of the cardiac muscle, when given a load, to shorten. Contractility increases when stimulated by action of the sympathetic nervous system and decreases when blood flow or oxygen delivery to the myocardium is impaired, as occurs in MI.
- *Afterload* refers to the degree of vascular resistance to ventricular contraction. Sources of resistance to contraction include the tone in the walls of the aorta, the large arteries, and the peripheral vascular tree (primarily the small arteries and arterioles), as well as the volume of blood already in the aorta.

Pathologic increases in preload and afterload, called *volume overload* and *pressure overload*, respectively, produce changes in ventricular function that may result in clinical heart failure, when the heart becomes ineffective as a pump.

Arterial Pulses and Blood Pressure

With each contraction, the LV ejects a volume of blood into the aorta that then perfuses the arterial tree. As the ensuing pressure wave moves rapidly through the arterial system, it generates the arterial pulse. Although the pressure wave travels quickly, many times faster than the blood itself, a palpable delay between ventricular contraction and peripheral pulses makes the pulses in the arms and legs unsuitable for timing events in the cardiac cycle.

Blood pressure in the arterial system varies during the cardiac cycle, peaking in systole and falling to its lowest trough in diastole (Fig. 16-16). These are the levels that are measured with the blood pressure cuff, or

sphygmomanometer. [Box 16-2](#) lists factors that can affect blood pressure. The difference between systolic and diastolic pressures is known as the *pulse pressure*.

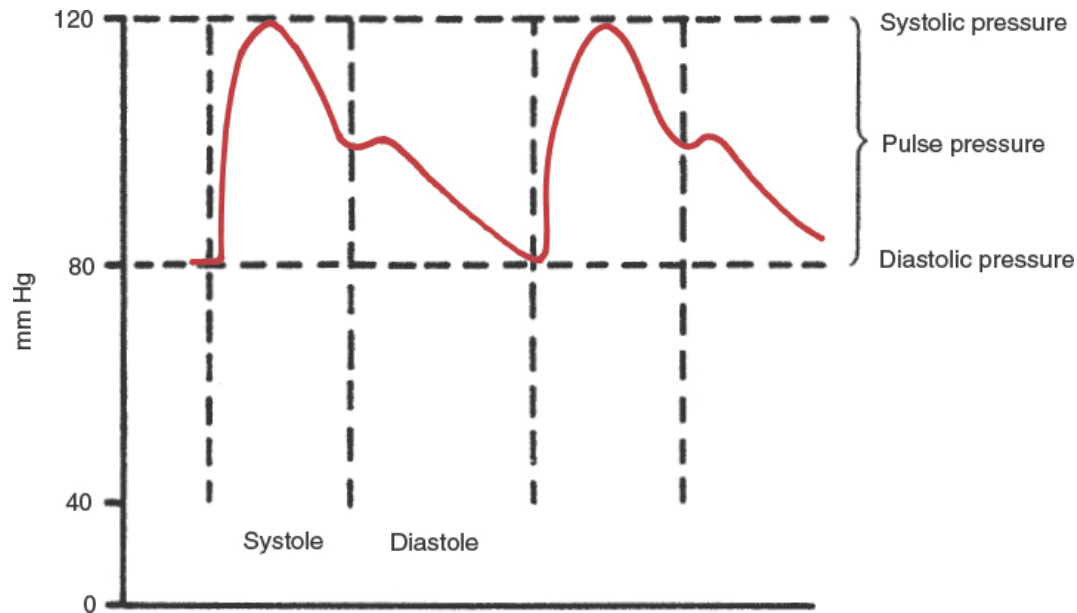

FIGURE 16-16. Blood pressure and pulse pressure in the cardiac cycle.

Box 16-2. Factors Affecting Blood Pressure

- Left ventricular stroke volume
- Distensibility of the aorta and the large arteries
- Peripheral vascular resistance, particularly at the arteriolar level
- Volume of blood in the arterial system

Changes in any of these four factors alter systolic pressure, diastolic pressure, or both. Blood pressure levels fluctuate strikingly throughout any 24-hour period, varying with physical activity; emotional state; pain; noise; environmental temperature; use of coffee, tobacco, and other drugs; and even time of day.

Jugular Venous Pressure and Pulsations

The jugular veins provide an important index of right heart pressures and cardiac function. [Jugular venous pressure \(JVP\)](#) reflects [right atrial pressure](#), which, in turn, equals [central venous pressure](#) and [right ventricular end-](#)

diastolic pressure. The JVP is best estimated from the right internal jugular vein, which has the most direct channel into the right atrium. Some affirm that the right external jugular vein can also be used.⁵ Because the jugular veins lie deep to the sternocleidomastoid (SCM) muscles, learn to identify the pulsations they transmit to the surface of the neck, briefly described below, and measure their highest point of oscillation.

See pp. 507–510 for more detailed discussion of the JVP and techniques for its examination.

Changing pressures in the right atrium during diastole and systole produce oscillations of filling and emptying in the jugular veins, or *jugular venous pulsations* (Fig. 16-17). Atrial contraction produces an *a wave* in the jugular veins just before S₁ and systole caused by retrograde blood flow into the neck veins, followed by the *x descent* of continued atrial relaxation. As right atrial pressure begins to rise with inflow from the vena cava during right ventricular systole, there is a second elevation, the *v wave*, followed by the *y descent* as blood passively empties from the right atrium into the RV during early and middiastole. A simplified way to remember the three peaks is: *a* for *a*trial contraction, *c* for *c*arotid transmission (although this may represent closure of the tricuspid valve),⁶ and *v* for *v*enous filling.

Abnormally prominent **cannon a waves** occur in increased resistance to right atrial contraction, as in tricuspid stenosis; also in severe first-, second-, and third-degree AV block, supraventricular tachycardia, junctional tachycardia, pulmonary hypertension, and pulmonic stenosis.

Absent *a waves* signal atrial fibrillation.

Increased *v waves* occur in tricuspid regurgitation, atrial septal defects, and constrictive pericarditis.

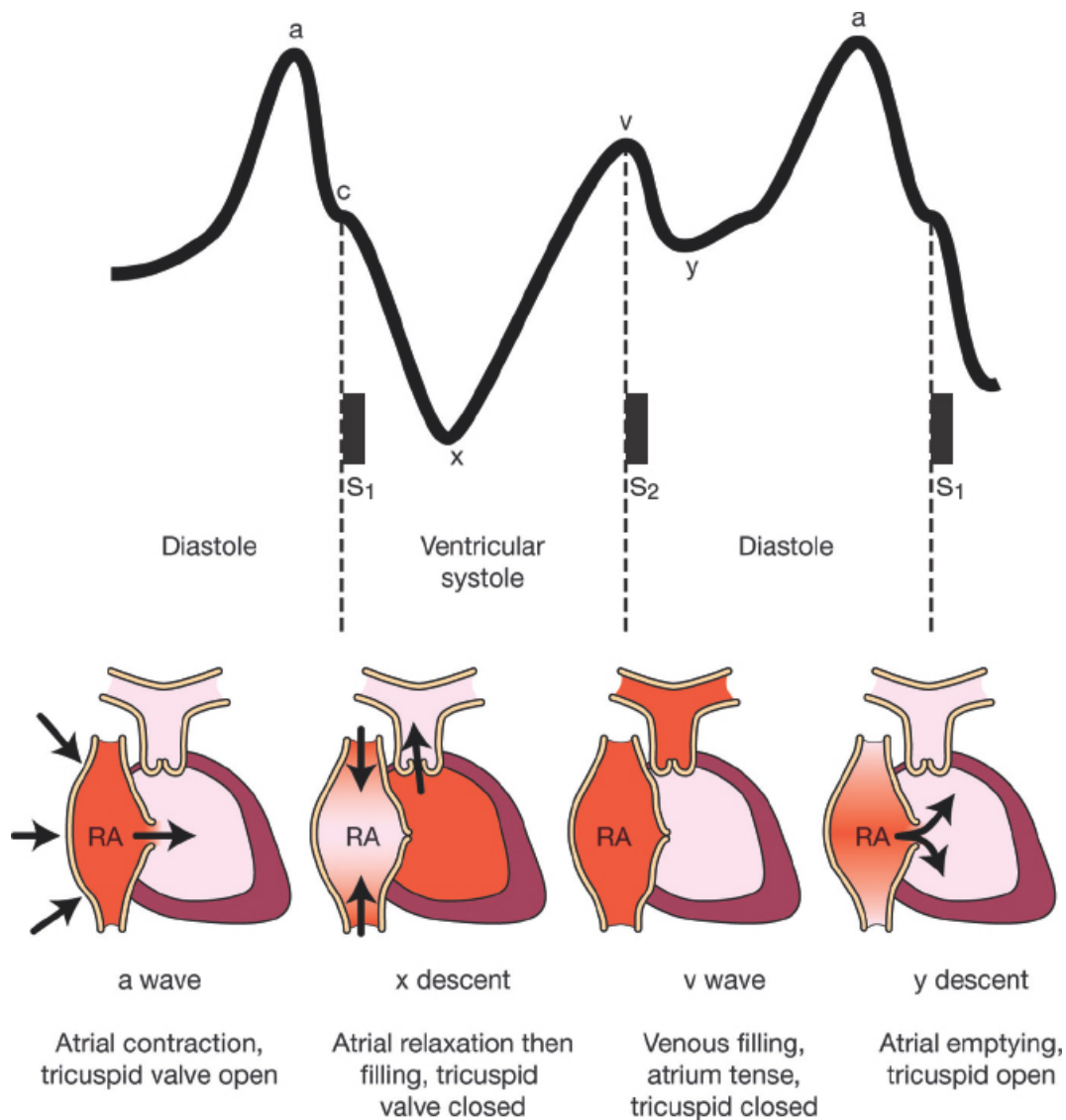

FIGURE 16-17. Jugular venous pulsations and corresponding wave patterns caused by changing pressures in the right atrium during diastole and systole.

Changes Over the Life Span

Aging may affect the location of the apical impulse, the pitch of heart sounds and murmurs, the stiffness of the arteries, and blood pressure. For example, the PMI is usually easily palpated in children and young adults; as the chest deepens in its anteroposterior (AP) diameter, the impulse gets harder to find. For the same reason, splitting of S₂ may be harder to hear in older people as its pulmonic component becomes less audible. Furthermore, at some time during the life span, almost everyone has a heart murmur. Most murmurs occur without other evidence of cardiovascular abnormality and are

considered normal variants. These common murmurs vary with age, and knowing their patterns helps you to distinguish normal from abnormal.

See Chapter 25, *Children: Infancy through Adolescence*, pp. 976–979, and Chapter 26, *Pregnant Woman*, p. 1097, for discussion of these murmurs.

Murmurs may originate in large blood vessels as well as in the heart. The jugular venous hum, which is common in children, may still be heard through young adulthood (see p. 556). A second more important example is the cervical systolic murmur, or bruit, which may be innocent in children but suspicious for atherosclerotic disease in adults.

HEALTH HISTORY: GENERAL APPROACH

In approaching the patient, you should seek answers to the three questions below that relate to the most common manifestations of cardiac disease:

- Is the blood supply to the heart adequate?
- Is the electrical system of the heart functioning normally?
- Is the heart adequately moving blood through the circulation and supplying the organs?

Determine if the patient is experiencing a chest pain syndrome and whether that syndrome worsens when the heart requires more oxygen such as when the patient is exercising. If the patient is experiencing palpitations, or the sensation of abnormal, irregular, or extra heart beats, consider disease of the conduction system of the heart. Finally, you must ensure that the heart is fulfilling its role as a pump. If the LV is not moving blood adequately, fluid will be retained in the lungs (*pulmonary edema*), and the patient will experience shortness of breath, especially with exertion or with lying flat (**orthopnea**). Additionally, the patient can experience lightheadedness or loss of consciousness if the blood supply to the brain is inadequate. If the RV is not moving blood adequately, fluid can build up in the legs, a condition known as *peripheral edema*.

See Chapter 17, *Peripheral Vascular System*, pp. 561–563.

It is important for you to remember that the end result of all heart disease is pump malfunction. The patient with an abnormal heart rhythm may present with loss of consciousness, as the abnormal rhythm prevents adequate LV function and cerebral perfusion. If the blood supply to the heart is compromised, patients can experience shortness of breath in addition to chest pain.

The final category of heart disease is valvular heart disease. Valvular heart disease usually presents without symptoms, but if symptoms are present, they are usually symptoms related to a failing heart.

Common or Concerning Symptoms

- Chest pain
- Palpitations
- Shortness of breath: dyspnea, orthopnea, or paroxysmal nocturnal dyspnea
- Swelling (*edema*)
- Fainting (*syncope*)

For chest symptoms, be systematic as you think through the range of possible cardiac and pulmonary etiologies as well as those outside the thoracic cavity. This section approaches chest symptoms from a cardiac standpoint, and includes the important symptoms of chest pain, palpitations, shortness of breath from orthopnea or paroxysmal nocturnal dyspnea (PND), swelling from edema, and fainting.

Review the Health History section of Chapter 15, Thorax and Lungs, pp. 449–453.

Chest Pain

Chest pain is one of the most serious of all patient complaints and accounts for 1% of primary care outpatient visits.⁷ It is the most common symptom of coronary heart disease (CHD), which affects over 15 million Americans age ≥ 20 years.⁸ In 2009, approximately 683,000 patients were hospitalized with an acute coronary syndrome, and, at present, the 1-year mortality for patients

who present with an ST elevation acute coronary syndrome is estimated between 7% and 18%.⁹ Classic exertional pain; pressure; or discomfort in the chest, shoulder, back, neck, or arm in angina pectoris is seen in 18% of patients with acute MI⁸; atypical descriptors also are common, such as cramping; grinding; pricking; or, rarely, tooth or jaw pain.¹⁰

Begin with open-ended questions . . . “Please tell me about any symptoms you might be having in your chest.” Then elicit more specific details. Ask the patient to point to the pain and describe all features of the symptom. Clarify:

- “Is the pain related to exertion?”
- “What kinds of activities bring on the pain?”
- “How intense is the pain, on a scale of 1 to 10?”
- “Does it radiate into the neck, shoulder, back, or down your arm?”

Anterior chest pain, often tearing or ripping and radiating into the back or neck, occurs in acute aortic dissection.¹¹

- “Are there any associated symptoms like shortness of breath, sweating, palpitations, or nausea?”
- “Does it ever wake you up at night?”
- “What do you do to make it better?”

It is important to quantify the patient’s baseline level of activity. Does the pain occur with climbing stairs? How many flights? How many steps? How about with walking—50 feet, one block, more? What about carrying heavy items, or such day-to-day activities as putting on clothes? How does this compare with these activities in the past? When did the symptoms appear or change? Quantifying the baseline level of activity helps establish both the *severity* of the patient’s symptoms and their *significance* as you consider the next steps for management.

Both men and women with acute coronary syndrome usually present with the classic symptoms of exertional angina; however, women, particularly those over age 65, are more likely to report atypical symptoms that may go unrecognized, such as upper back, neck, or jaw pain; shortness of breath;

paroxysmal nocturnal dyspnea; nausea or vomiting; and fatigue, making careful history-taking especially important.^{12,13} Failure to identify cardiac causes of chest pain can have dire consequences. Inappropriate discharge from the emergency room results in a 25% mortality rate.¹⁴

Causes of chest pain in the absence of obstructive coronary artery disease on angiogram include microvascular coronary dysfunction and abnormal cardiac nociception, which require specialized testing.¹² Roughly half of women with chest pain and normal angiograms have microvascular coronary dysfunction.

Acute coronary syndrome is increasingly used to describe the clinical syndromes caused by acute myocardial ischemia, which include unstable angina, non–ST elevation MI, and ST elevation infarction.¹⁵

As you evaluate your patient's history of chest pain, always consider life-threatening diagnoses such as angina pectoris, MI, dissecting aortic aneurysm, and pulmonary embolus.^{7,11,16,17} Learn to distinguish cardiovascular causes from disorders of the pericardium, trachea and bronchi, parietal pleura, esophagus, and chest wall as well as from extrathoracic causes in the neck, shoulder, gallbladder, and stomach.

See Table 15-3, Chest Pain, pp. 478–479, in Chapter 15, Thorax and Lungs.

Palpitations

Palpitations involve an unpleasant awareness of the heartbeat. Patients use various terms to describe palpitations such as skipping, racing, fluttering, pounding, or stopping of the heart. Palpitations may be irregular, rapidly slow down or accelerate, or arise from the increased forcefulness of cardiac contraction. Palpitations do not necessarily mean heart disease.

Anxious and hyperthyroid patients may report palpitations.

The most serious dysrhythmias, such as ventricular tachycardia, often do not produce palpitations.

See Table 16-1, Selected Heart Rates and Rhythms, and Table 16-2, Selected Irregular Rhythms, for selected heart rates and rhythms (pp. 540–541).

If there are symptoms or signs of irregular heart action, obtain an ECG. This includes atrial fibrillation, which causes an “irregularly irregular” pulse often identified at the bedside.

Reword your questions if needed—“Are you ever aware of your heartbeat? What is it like?” Ask the patient to tap out the rhythm with a hand or finger. Was it fast or slow? Regular or irregular? How long did it last? If there was an episode of rapid heartbeats, did they start and stop suddenly or gradually? For this group of symptoms, an ECG is indicated.

Clues in the history include transient skips and flip-flops (possible premature contractions); rapid regular beating of sudden onset and offset (possible paroxysmal supraventricular tachycardia); and a rapid regular rate of <120 beats/min, especially if gradually starting and stopping (possible sinus tachycardia).

Teach selected patients how to take serial measurements of their pulse rates in case they have further episodes.

Shortness of Breath

Shortness of breath is a common patient concern that can represent *dyspnea*, *orthopnea*, or *paroxysmal nocturnal dyspnea (PND)*. *Dyspnea* is an uncomfortable awareness of breathing that is inappropriate to a given level of exertion. This complaint is common in patients with cardiac or pulmonary problems.

As with chest pain, it is important to quantify how the current shortness of breath started and how it has changed or not, over time. Does this occur at rest, during exercise, or after exertion? Sudden shortness of breath has different implications in an athlete compared to a person who only walks from one room to another.

Sudden dyspnea occurs in pulmonary embolus, spontaneous pneumothorax, and anxiety.

Ask if the patient can lie down flat without getting short of breath. *Orthopnea* is dyspnea that occurs when the patient is supine and improves when the patient sits up. Classically, it is quantified by the number of pillows the patient uses for sleeping, or by the fact that the patient needs to sleep sitting up. Make sure that the patient is using extra pillows or sleeping upright due to shortness of breath and not due to other causes.

Orthopnea and PND occur in left ventricular heart failure and mitral stenosis and also in obstructive lung disease.

Ask, “Do you experience any nighttime episodes of sudden dyspnea that awakens you usually 1 or 2 hours after falling sleep, prompting you to sit up and stand up?” This is called *paroxysmal nocturnal dyspnea (PND)*. Ask also about any associated wheezing and coughing. The episode usually subsides but may recur at about the same time on subsequent nights.

PND may be mimicked by nocturnal asthma attacks.

See Table 15-1, Dyspnea, pp. 472–473, in Chapter 15, Thorax and Lungs.

Swelling (Edema)

Swelling, or *edema*, refers to the accumulation of excessive fluid in the extravascular interstitial space. Interstitial tissue can absorb up to 5 L of fluid, accommodating up to a 10% weight gain, before pitting edema appears.^{18,19} Causes vary from systemic to local. Focus on the location, timing, and setting of the swelling and on associated symptoms. “Have you had any swelling anywhere? Where? Anywhere else? When does it occur? Is it worse in the morning or at night? Do your shoes get tight?”

Causes are frequently cardiac (right or left ventricular dysfunction; pulmonary hypertension) or pulmonary (obstructive lung disease)²⁰ but can also be nutritional (hypoalbuminemia), and/or positional. *Dependent edema* appears in the lowest body parts: the feet and lower legs when sitting, or the sacrum when bedridden. *Anasarca* is severe generalized edema extending to the sacrum and abdomen.

Continue with “Are the rings tight on your fingers? Are your eyelids puffy or swollen in the morning? Have you had to let out your belt?” Also, “Have your clothes gotten tight around the middle?” Consider asking patients who retain fluid to record daily morning weights because edema may not be obvious until several liters of extra fluid have accumulated; however, rapid weight gain (more than 1 to 2 lb/day) will occur prior to visible edema.

Look for the periorbital puffiness and tight rings of nephrotic syndrome and an enlarged waistline from ascites and liver failure.

Fainting (Syncope)

Fainting, blacking out, or **syncope**, is a transient loss of consciousness followed by recovery. This is usually caused by vasovagal syncope, which is further discussed in [Chapter 24](#), Nervous System, p. 857, and see [Table 16-3](#), Syncope and Similar Disorders, pp. 542–545 for discussion of the symptoms and causes of syncope.

The more concerning causes of syncope involve the heart not providing adequate blood flow to the brain, as occurs in end-stage heart failure and arrhythmias.

PHYSICAL EXAMINATION: GENERAL APPROACH

Listening to the heart has come to epitomize the art of bedside diagnosis. Mastering the skills of cardiac examination requires patience, practice, and repetition—a process especially vulnerable to evolving technology and the time constraints of clinical practice.^{21,22} Many reports attest to the current decline in physical examination skills, well documented for the cardiovascular system at all levels of training.^{23–25} In fact, cardiac point-of-care ultrasound for the purpose of rapid, bedside cardiac assessment has changed practice. Currently, it is used to enhance the physical examination and as a teaching tool for understanding cardiac anatomy and physiology.²⁶

Although the main focus of your cardiovascular examination will be on auscultation, other parts of the physical examination will yield even more important information that answers the question: Is the heart adequately providing blood to the remainder of the body? In addition, knowing how well these findings, by themselves or in concert with others, predict the presence or absence of cardiac disease is vitally important. The “test characteristics” of cardiac findings, such as sensitivity, specificity, and likelihood ratios, are provided when pertinent and available. Students can also turn to several excellent resources for more detailed information.^{27,28}

In the physical examination of the cardiovascular system, remember to answer the following questions to assess the integrity of the pump:

- Is the forward pump function normal?
 - Is the blood pressure in normal range?
 - Are the extremities well perfused?
 - Are the pulses brisk and easily palpable?
 - Is the JVP normal?
 - Is there edema in the lower extremities?

See Chapter 17, Peripheral Vascular System, pp. 561–563.

- Is the heart normal in size?
 - Is the point of maximal impulse displaced, or over the right ventricle?
- Is there evidence of valvular heart disease?
 - Are there any systolic or diastolic murmurs?
- Is there pulmonary edema?

See Chapter 15, Thorax and Lungs, pp. 451–453.

TECHNIQUES OF EXAMINATION

Key Components of the Cardiovascular Examination

- Note general appearance and measure blood pressure and heart rate.
- Estimate the level of jugular venous pressure.
- Auscultate the carotids (bruit) one at a time.
- Palpate the carotid pulse including carotid upstroke (amplitude, contour, timing) and presence of a thrill.
- Inspect the anterior chest wall (apical impulse, precordial movements).
- Palpate the precordium for any heaves, thrills, or palpable heart sounds.
- Palpate and locate the PMI or apical impulse.
- Palpate for a systolic impulse of the right ventricle, pulmonary artery, and aortic outflow tract areas on the chest wall.
- Auscultate S₁ and S₂ in six positions from the base to the apex.
- Identify physiologic and paradoxical splitting of S₂.
- Auscultate and recognize abnormal sounds in early diastole, including an S₃ and OS of mitral stenosis and an S₄ later in diastole.
- Distinguish systolic and diastolic murmurs, using maneuvers when needed. If present, identify their timing, shape, grade, location, radiation, pitch, and quality.

Blood Pressure and Heart Rate

Note the patient's general appearance and vital signs. The patient's general appearance provides many clues to cardiac illness, so pay special attention to the patient's color, respiratory rate, and level of anxiety, in addition to blood pressure and heart rate. Since auscultation is so important for detecting subtle findings, examine the patient in a quiet comfortable room where distractions and noise are at a minimum.

As you begin, *review the blood pressure and heart rate* recorded at the start of the visit. If you need to repeat these measurements, or if they have not already been done, measure the blood pressure and heart rate using optimal technique.^{29,30}

See Chapter 8, General Survey, Vital Signs, and Pain, pp. 220–229.

In brief review, after letting the patient rest for at least 5 minutes in a quiet setting with feet on the floor, choose a correctly sized cuff and position the patient's unclothed arm at heart level, either resting on a table if the patient is seated, or supported at midchest level if supine or standing. Heart level is usually at the fourth intercostal space at the sternum. Make sure the bladder of the cuff is centered over the brachial artery. Inflate the cuff approximately 30 mm Hg above the pressure at which the brachial or radial pulse disappears. As you deflate the cuff, listen first for the *Korotkoff sounds* of at least two consecutive heartbeats; these mark the *systolic* pressure. Then listen for the disappearance point of the heartbeats, which marks the *diastolic* pressure. For *heart rate*, palpate the radial pulse using the pads of your index and middle fingers, or auscultate the apical pulse with your stethoscope. At higher arm levels, the blood pressure recordings will be lower; at lower levels, the blood pressure recordings will be higher.

A growing literature documents the poor reliability of clinic blood pressure measurements.^{31,32} Multiple averaged measurements improve precision, especially when using automated home and ambulatory blood pressure readings, which are more reliable, accurate, and better correlated with cardiovascular outcomes than clinic readings. See Box 8-7, Out-of-Office Methods for Measuring Blood Pressure, p. 228, in Chapter 8, General Survey, Vital Signs, and Pain.

Jugular Venous Pressure

Identify and estimate the jugular venous pressure (JVP). Estimating the JVP is one of the most important and frequently used skills of physical examination. The JVP closely parallels pressure in the right atrium, or central venous pressure, related primarily to volume in the venous system.³³

Identifying the Jugular Venous Pressure.

The JVP is best assessed from pulsations in the right internal jugular vein, which is directly in line with the superior vena cava and right atrium.^{34–36} The internal jugular veins lie deep to the SCM muscles in the neck and are

not directly visible, so you must learn to identify the pulsations of the internal jugular vein that are transmitted to the surface of the neck (Fig. 16-18). Pulsations in the *right external jugular vein* can also be used,⁵ but the route from the vena cava is more tortuous, and examination can be impaired by kinking and obstruction at the base of the neck and by obesity.^{34,37} Note that the jugular veins and pulsations are difficult to see in children under 12 years of age, so inspection is not useful in this age group.

See discussion of the double peak of the *a* and *v* waves and of the *x* and *y* descent on p. 500.

Although the JVP accurately predicts elevations in fluid volume in heart failure, its prognostic value for heart failure outcomes and mortality is unclear.³⁸

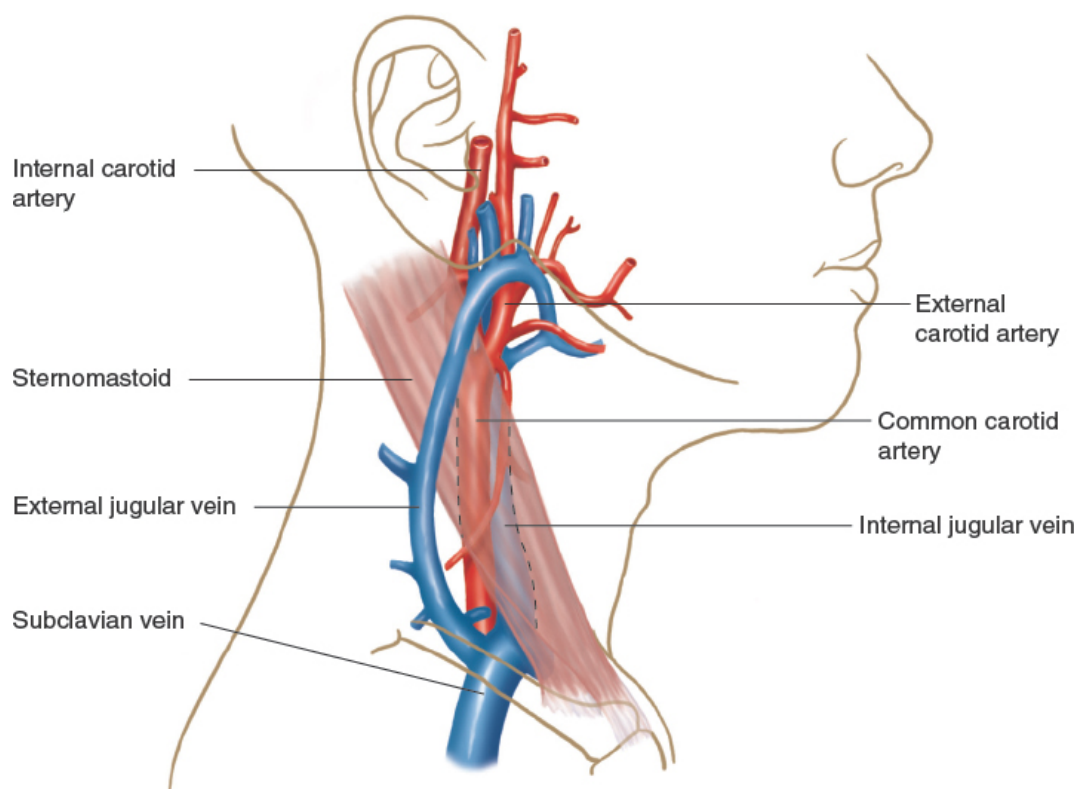

FIGURE 16-18. Internal and external jugular veins.

Pressure changes from right atrial filling, contraction, and emptying cause fluctuations in the JVP and its waveforms that are visible to the examiner. The dominant movement of the JVP is inward, coinciding with the *x*

descent.³⁴ In contrast, the dominant movement of the carotid pulse, often confused with the JVP, is outward. Careful observation of the fluctuations of the JVP yields clues about volume status, right and left ventricular function, patency of the tricuspid and pulmonary valves, pressures in the pericardium, and arrhythmias caused by junctional rhythms and AV blocks.

JVP falls with loss of blood or decreased venous vascular tone and increases with right or left heart failure, pulmonary hypertension, tricuspid stenosis, AV dissociation, increased venous vascular tone, and pericardial compression or tamponade.

Measuring the Jugular Venous Pressure.

To estimate the level of the JVP, learn to find the *highest point of oscillation in the internal jugular vein* or, alternatively, the point above which the external jugular vein appears collapsed. The JVP is usually measured in vertical distance above the *sternal angle* (also called the *angle of Louis*), the bony ridge located around T4 adjacent to the second rib where the manubrium joins the body of the sternum.

Study carefully the illustrations in Figure 16-19. Note that in the three positions, the sternal angle remains roughly 5 cm above the right mid-atrium. In this patient, the pressure in the internal jugular vein is somewhat elevated.

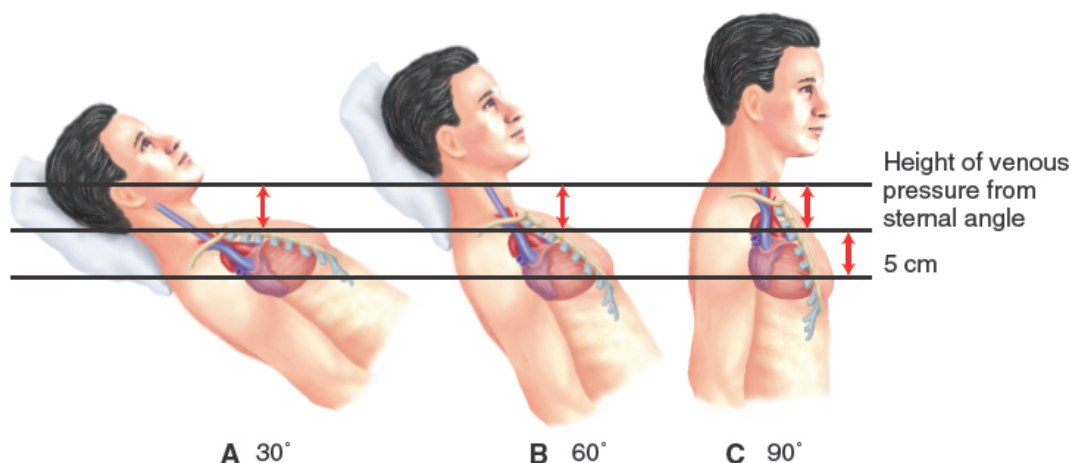

FIGURE 16-19. JVP height remains relatively constant in three positions. Sometimes, the JVP can only be detected while the patient is recumbent or upright.

- In *Position A*, the head of the bed is raised to the usual level, approximately 30°, but the JVP cannot be measured because the *level of oscillation*, or *meniscus*, is above the jaw and, therefore, not visible.
- In *Position B*, the head of the bed is raised to 60°. The “top” of the internal jugular vein is now easily visible, so the vertical distance from the sternal angle or right atrium can now be measured.
- In *Position C*, the patient is upright, and the veins are barely discernible above the clavicle, making measurement untenable.

Note that the height of the venous pressure as measured from the sternal angle is *similar* in all three positions, but your ability to *measure* the height of the column of venous blood, or JVP, differs according to how you position the patient.

To help you learn the techniques for this challenging portion of the cardiac examination, steps for assessing the JVP are outlined in [Box 16-3](#).

Box 16-3. Steps for Measuring the Jugular Venous Pressure

1. Make the patient comfortable. Raise the head slightly on a pillow to relax the SCM muscles.
2. Raise the head of the bed or examining table to about 30°. Turn the patient's head slightly away from the side you are inspecting.
3. Use tangential lighting and examine both sides of the neck. Identify the external jugular vein on each side, then find the internal jugular venous pulsations.
4. If necessary, raise or lower the head of the bed until you can see the oscillation point or meniscus of the internal jugular venous pulsations in the lower half of the neck.
5. Focus on the right internal jugular vein. Look for pulsations in the suprasternal notch, between the attachments of the SCM muscle on the sternum and clavicle, or just posterior to the SCM. Distinguish the pulsations of the internal jugular vein from those of the carotid artery (see [Box 16-4](#)).
6. Identify the highest point of pulsation in the right jugular vein. Extend a long rectangular object or card horizontally from this point and a centimeter ruler vertically from the sternal angle, making an exact right angle. Measure the vertical distance in centimeters above the sternal angle where the horizontal object crosses the ruler and add to this distance 5 cm, the distance from the sternal angle to the center of the right atrium ([Fig. 16-20](#)). The sum is the JVP.

Distinguishing Jugular Venous Pulsations from Carotid Pulsations.

The features listed in [Box 16-4](#) help to distinguish jugular from carotid artery pulsations.

Box 16-4. Distinguishing Internal Jugular and Carotid Pulsations

Internal Jugular Pulsations	Carotid Pulsations
<ul style="list-style-type: none">▪ Rarely palpable▪ Soft biphasic undulating quality, usually with two elevations and <i>characteristic inward deflection</i> (x descent)▪ Pulsations eliminated by light pressure on the vein(s) just above the sternal end of the clavicle▪ Height of pulsations changes with position, normally dropping as the patient becomes more upright▪ Height of pulsations usually falls with inspiration	<ul style="list-style-type: none">▪ Palpable▪ A more vigorous thrust with a <i>single outward component</i>▪ Pulsations not eliminated by pressure on veins at sternal end of clavicle▪ Height of pulsations unchanged by position▪ Height of pulsations not affected by inspiration

Jugular Venous Pressure and Volume Status.

As you begin your assessment, consider the patient's volume status and whether you need to alter the elevation of the head of the bed or examining table. The usual starting position for the head of the bed or examining table when assessing the JVP is 30°. Turn the patient's head lightly to the left, then the right, and identify the external jugular vein on each side. Then focus on the internal jugular venous pulsations on the right, transmitted from deep in the neck to the overlying soft tissues. The JVP is the highest oscillation point, or meniscus, of the jugular venous pulsations that is usually evident in euvolemic patients.

Some authors report that at 30° to 45°, the estimated JVP may be 3 cm lower than catheter measurements from the right mid-atrium.^{39,40}

In conditions wherein you anticipate that *the JVP will be low*, you may have to *lower the head of the bed*, sometimes even to 0°, to see the point of oscillation best. Likewise, if you suspect that *the JVP will be high*, you may have to *raise the head of the bed*. In some patients, the JVP will only be measurable when the patient is upright.



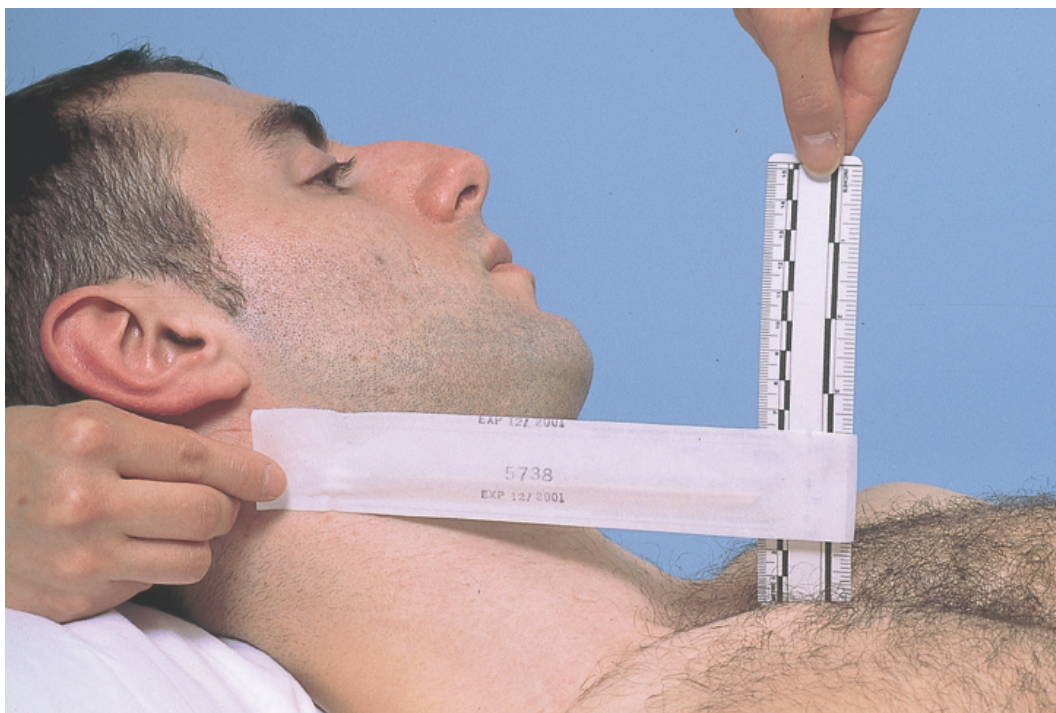

FIGURE 16-20. Measuring the JVP with a horizontal card and vertical ruler.

JVP measured at >3 cm above the sternal angle, or more than 8 cm in total distance above the right atrium, is considered *elevated above normal*.

An elevated JVP is highly correlated with both acute and chronic heart failure.^{34,41–44} It is also seen in tricuspid stenosis, chronic pulmonary hypertension, superior vena cava obstruction, cardiac tamponade, and constrictive pericarditis.^{45–47}

An elevated JVP is $>95\%$ specific for an increased left ventricular end-diastolic pressure and low left ventricular EF, although its role as a predictor of hospitalization and death from heart failure is less clear.^{44,48}

In patients with obstructive lung disease, the JVP can appear elevated on expiration, but the veins collapse on inspiration. This finding does not indicate heart failure.

Carotid Arteries

Auscultation.

Next, *auscultate both the carotid arteries to listen for a bruit*. As the presence of carotid atherosclerosis could potentially narrow the carotid arteries, it is important to auscultate the carotid arteries prior to palpating the carotid pulse.

The most feared complication of carotid artery palpation is the dislodgment of an atherosclerotic plaque, which could result in stroke.

A **bruit** is a murmur-like sound arising from turbulent arterial blood flow. Ask the patient to stop breathing for ~10 seconds, then listen with the diaphragm of the stethoscope, which generally detects the higher-frequency sounds of arterial bruits better than the bell.⁴⁹

Note that higher-grade stenoses may have lower-frequency or even absent sounds, more amenable to detection with the bell.

Place the diaphragm near the upper end of the thyroid cartilage below the angle of the jaw, which overlies the bifurcation of the common carotid artery into the external and internal carotid arteries. A bruit in this location is less likely to be confused with a transmitted murmur from the heart or subclavian or vertebral artery bruits. In some patients, carotid bruits may only be detected by auscultation over the mastoid process, posterior to the ear.

Although usually caused by atherosclerotic luminal stenosis, bruits are also caused by a tortuous carotid artery, external carotid arterial disease, aortic stenosis, the hypervascularity of hyperthyroidism, and external compression from thoracic outlet syndrome. Bruits do not correlate with clinically significant underlying disease.^{6,50,51}

Listen for bruits in older patients and patients with suspected cerebrovascular disease.

Carotid artery stenosis causes ~10% of ischemic strokes and doubles the risk of coronary heart disease. In the NASCENT study, patients with 70% carotid stenosis had a stroke rate of

24% after 1.5 years, and those with 50% to 69% stenosis had a stroke rate of 22% over 5 years.⁵²

Palpation.

Next, *palpate the carotid pulse, including the carotid upstroke*, its amplitude and contour, and the presence or absence of *thrills*. The carotid pulse provides valuable information about cardiac function, especially aortic valve stenosis and regurgitation.

For irregular rhythms, see Table 16-1, Selected Heart Rates and Rhythms, p. 540, and Table 16-2, Selected Irregular Rhythms, p. 541.

To assess *amplitude and contour*, the patient should be supine with the head of the bed elevated to about 30°. First inspect the neck for carotid pulsations, often visible just medial to the SCM muscles. Then place your index and middle fingers (Fig. 16-21) or left thumb (Fig. 16-22) on the right carotid artery in the lower third of the neck and palpate for pulsations.

A tortuous and kinked carotid artery may produce a unilateral pulsatile bulge.



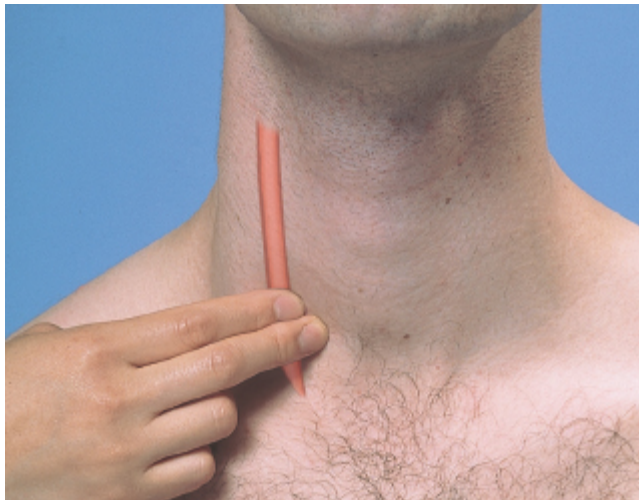

FIGURE 16-21. Palpating the carotid pulse with index and middle fingers.



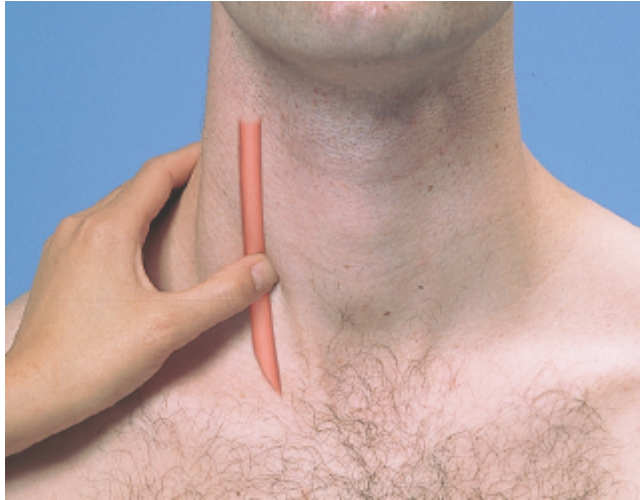

FIGURE 16-22. Palpating the carotid pulse with the thumb.

Causes of decreased pulsations include decreased stroke volume from shock or MI and local atherosclerotic narrowing or occlusion.

Press just inside the medial border of a relaxed SCM muscle, roughly *at the level of the cricoid cartilage*. Avoid pressing on the *carotid sinus*, which lies adjacent to the top of the thyroid cartilage. For the left carotid artery, use your right fingers or thumb. **Never palpate both carotid arteries at the same time. This may decrease blood flow to the brain and induce syncope.** Slowly increase pressure until you feel a maximal pulsation, then slowly decrease pressure until you best sense the arterial pressure and contour. Assess the pulse characteristics listed in [Box 16-5](#).

Pressure on the carotid sinus may cause reflex bradycardia or drop in blood pressure.

Box 16-5. Assessment Characteristics of the Carotid Pulse

- The *amplitude of the pulse*. This correlates reasonably well with the pulse pressure.
- The *contour of the pulse wave*, namely the speed of the upstroke, the duration of its summit, and the speed of the downstroke. The normal upstroke is *brisk*; it is smooth, rapid, and follows S_1 almost immediately. The summit is smooth, rounded, and roughly midsystolic. The downstroke is less abrupt than the upstroke.
- Any *variations in amplitude*, either from beat to beat or with respiration.

- *The timing of the carotid upstroke in relation to S₁ and S₂.* Note that the normal carotid upstroke follows S₁ and precedes S₂. This relationship is very helpful in correctly identifying S₁ and S₂, especially when the heart rate is increased and the duration of diastole, normally longer than systole, is shortened and approaches the duration of systole.

The carotid pulse is small, *thready* (barely detectable), or weak in cardiogenic shock; the pulse is bounding in aortic regurgitation.

The carotid upstroke is delayed in aortic stenosis.

See Table 16-4, Abnormalities of the Arterial Pulse and Pressure Waves, p. 546.

Thrills. As you palpate the carotid artery, you may detect vibrations, or **thrills**, like the throat vibrations of a cat when it purrs.

Thrills in aortic stenosis are transmitted to the carotid arteries from the suprasternal notch or second right intercostal space.

Pulsus Alternans. In **pulsus alternans**, the rhythm of the pulse remains *regular*, but the *force* of the arterial pulse alternates because of alternating strong and weak ventricular contractions. **Pulsus alternans almost always indicates severe left ventricular dysfunction.** It is usually best felt by applying light pressure on the radial or femoral arteries. Use a blood pressure cuff to confirm your finding. After raising the cuff pressure, lower it slowly to just below the systolic level. The initial Korotkoff sounds are the strong beats. As you lower the cuff, you will hear the softer sounds of the alternating weak beats, which will eventually disappear, causing the remaining Korotkoff sounds to double.

Alternately loud and soft Korotkoff sounds or a sudden doubling of the apparent heart rate as the cuff pressure declines signals pulsus alternans.

Placing the patient in the upright position may accentuate this finding.

Paradoxical Pulse.

Paradoxical pulse or **pulsus paradoxus** is a greater-than-normal drop in systolic blood pressure during inspiration. If the pulse varies in amplitude with respiration or you suspect cardiac tamponade (because of jugular venous distention, dyspnea, tachycardia, muffled heart tones, or hypotension), use a blood pressure cuff to check for a *paradoxical pulse*. As the patient breathes quietly, lower the cuff pressure to the systolic level. Note the pressure level at which the first sounds can be heard. Then drop the pressure very slowly until sounds can be heard throughout the respiratory cycle. Again, note the pressure level. The difference between these two levels is normally no greater than 3 or 4 mm Hg.

The pressure when Korotkoff sounds are first heard is the highest systolic pressure during the respiratory cycle. The pressure when sounds are heard throughout the cycle is the lowest systolic pressure. A difference between these levels of ≥ 10 mm Hg to 12 mm Hg constitutes a *paradoxical pulse*.

Paradoxical pulse is found in pericardial tamponade, a life-threatening condition. It is also (more commonly) found in acute asthma and obstructive pulmonary disease. It also occurs in constrictive pericarditis and acute pulmonary embolism.

Pulsus alternans and a bigeminal pulse vary beat to beat; a paradoxical pulse varies with respiration.

In patients with carotid obstruction, kinking, or thrills, assess the pulse in the *brachial artery*, applying the techniques described previously for determining amplitude and contour.

Heart

Positioning the Patient.

For the precordial examination, stand at the patient's right side. The patient should be supine, with the upper body and head of the bed or examining table raised to about 30°. To assess the PMI and extra heart sounds such as S₃ or S₄, ask the patient to turn to the left side—the *left lateral decubitus position*, which brings the ventricular apex closer to the chest wall. To bring the left ventricular outflow tract closer to the chest wall and improve detection of

aortic regurgitation, have the patient sit up, lean forward, and exhale. See Box 16-6 for the patient positions and a suggested sequence for the examination.

Location and Timing of Cardiac Findings.

Identify both the anatomical location of impulses, heart sounds, and murmurs and where they fall in the cardiac cycle. Remember to integrate your findings with the characteristics of the patient’s JVP and carotid upstroke.

- Identify the *anatomical location* of cardiac findings in terms of intercostal spaces and the distance of the PMI from the midclavicular line. The midclavicular line correlates with left ventricular pathology, as long as the midpoint between the acromioclavicular and sternoclavicular joints is carefully identified.⁵³
- Identify the *timing of impulses, sounds, and murmurs* in relation to the cardiac cycle. Timing of sounds is often possible through auscultation alone but aided by inspection and palpation as well. In most patients with normal or slow heart rates, it is easy to identify the paired heart sounds of S₁ and S₂ that mark the onset of systole and diastole. The relatively long diastolic interval after S₂ separates one pair from the next (Fig. 16-23).

Box 16-6. Sequence of Patient Positions in the Cardiac Examination

Patient Position	Examination	Accentuated Abnormal Findings
Supine, with the head elevated 30°	After examining the JVP and carotid pulse, inspect and palpate the precordium: the second right and left intercostal spaces; the RV; and the LV, including the apical impulse (diameter, location).	
Left lateral decubitus	Palpate the apical impulse to assess its diameter. Listen at the apex with the <i>bell</i> of the stethoscope.	Left lateral decubitus: low-pitched extra sounds such as an S ₃ , opening snap, diastolic

		rumble of <i>mitral stenosis</i>
Supine, with the head elevated 30°	Listen at the second right and left intercostal spaces, down the left sternal border to the fourth and fifth intercostal spaces, and across to the apex the six listening areas with the <i>diaphragm</i> , then the <i>bell</i> (see p. 521). As indicated, listen at the lower right sternal border for right-sided murmurs and sounds, often accentuated with inspiration, with the <i>diaphragm</i> and <i>bell</i> .	
Sitting, leaning forward, after full exhalation	Listen down the left sternal border and at the apex with the <i>diaphragm</i> .	Sitting, leaning forward: Soft decrescendo higher-pitched diastolic murmur of <i>aortic regurgitation</i>

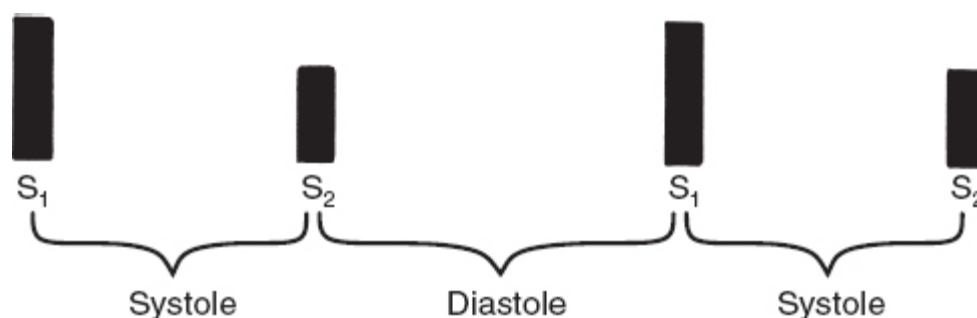

FIGURE 16-23. Diastole (S₂ to S₁) lasts longer than systole (S₁ to S₂).

The relative intensity of S₁ and S₂ is also helpful. **S₁ is usually louder than S₂ at the apex; S₂ is usually louder than S₁ at the base.**

“*Inching*” your stethoscope also helps clarify the timing of S₁ and S₂. Return to a place on the chest, typically the base, where it is easy to identify S₁ and S₂. Get their rhythm clearly in mind. Then inch your stethoscope down the left sternal border in steps until you hear changes in the sounds.

At times, the intensities of S₁ and S₂ may be abnormal, or, at rapid heart rates, the duration of diastole may shorten, making it difficult to distinguish systole from diastole. **Palpation of the carotid artery during auscultation is an invaluable aid to the timing of sounds and murmurs.** Since the carotid upstroke always occurs in systole immediately after S₁, sounds or murmurs

coinciding with the upstroke are systolic; sounds or murmurs following the carotid upstroke are diastolic.

S_1 is diminished in first-degree heart block; S_2 is diminished in aortic stenosis.

Inspection.

Carefully inspect the anterior chest, which may reveal the location of the *apical impulse* or *PMI*, or less commonly, the ventricular movements of a left-sided S_3 or S_4 . Shine a tangential light across the chest wall over the cardiac apex to make these movements more visible. Plan to further characterize these movements as you proceed to palpation. Keep in mind the anatomic locations diagrammed in [Figure 16-24](#).

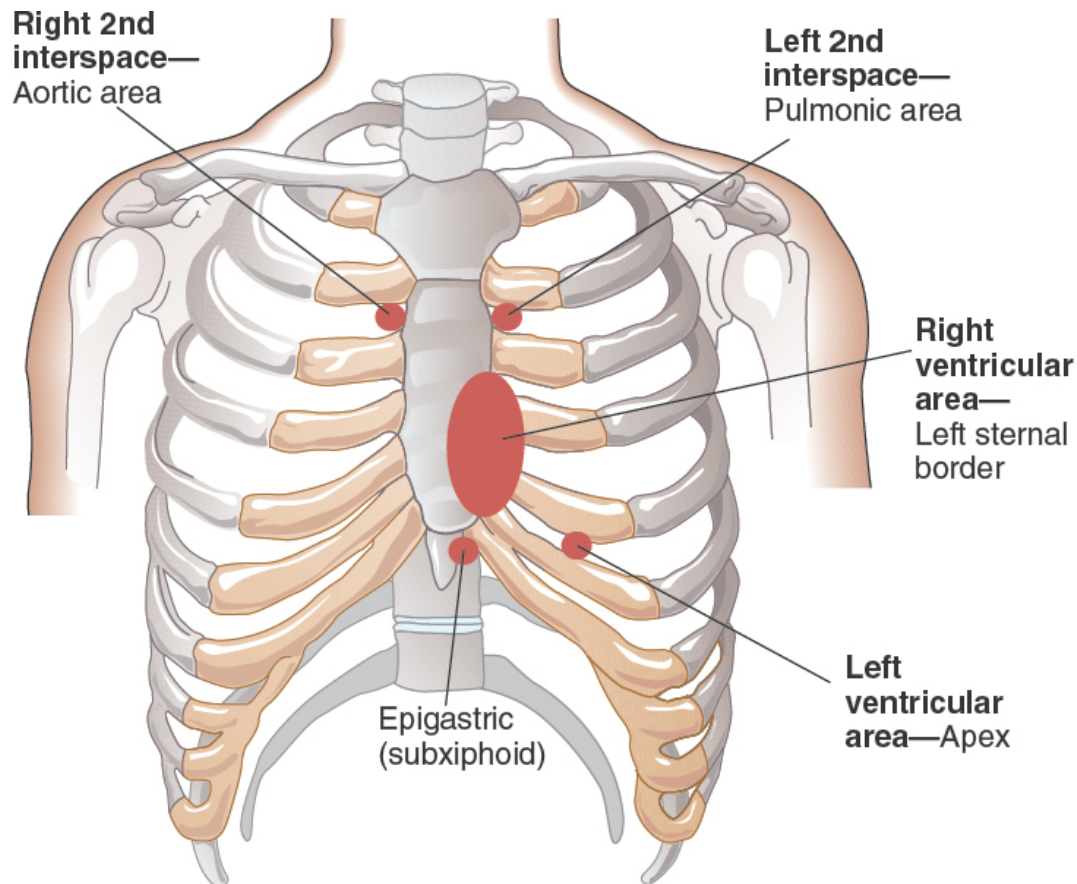

FIGURE 16-24. Palpation areas on the chest wall.

Palpation.

Next, palpate the chest wall for:

- Heave
- Thrill
- Palpable S₁ and S₂
- Palpable S₃ or S₄
- Apical impulse and PMI
- Systolic impulse of the RV
- Pulmonary artery area
- Aortic outflow area

Palpation is less useful in patients with a thickened chest wall (obesity) or increased AP diameter (obstructive lung disease).

Palpation of the chest wall provides considerable information to the examiner and should not be neglected. Begin with general palpation of the chest wall. In women, keeping the right chest draped, gently lift the breast with your left hand or ask the woman to do this to assist you. Then using the techniques below, palpate in the second right intercostal space, the second left intercostal space, along the sternal border, and at the apex for heaves, lifts, thrills, impulses from the RV, and the four heart sounds.

Heaves and Thrills. To palpate **heaves**, use your palm and/or hold your fingerpads flat or obliquely against the chest. Heaves are sustained impulses that rhythmically lift your fingers, usually produced by an enlarged right or left ventricle (depending on the location of the heave) and occasionally by ventricular aneurysms.

For *thrills*, press the ball of your hand (the padded area of your palm near the wrist) firmly on the chest to check for a buzzing or vibratory sensation caused by underlying turbulent flow. If present, auscultate the same area for murmurs. Conversely, once a murmur is detected, it is easier to palpate a thrill in the position that accentuates the murmur, such as the leaning forward position after detecting aortic regurgitation.

The presence of a thrill changes the grading of the murmur, as described on p. 553.

Palpate impulses from the *RV* in the right ventricular area, normally at the lower left sternal border and in the subxiphoid area (see p. 519).

Palpating S_1 , S_2 , S_3 , and S_4 . To palpate S_1 and S_2 , using firm pressure, place your right hand on the chest wall. With your left index and middle fingers, palpate the carotid upstroke to identify S_1 and S_2 just before and just after the upstroke. S_1 and S_2 are usually not palpable.

For S_3 and S_4 , position the patient in the left lateral decubitus position, then palpate the cardiac apex gently with one finger as the patient exhales and briefly stops breathing. By marking an X on the apex, you may be able to palpate these brief early and late diastolic ventricular movements that are synchronous with pathologic third and fourth heart sounds.

A brief early to middiastolic impulse represents a palpable S_3 ; an outward movement just before S_1 signifies a palpable S_4 .

Apical Impulse and Point of Maximal Impulse. Next, *identify the apical impulse and the point of maximal impulse (PMI)*. The apical impulse represents the brief early pulsation of the LV as it moves anteriorly during systole and contacts the chest wall. **In most examinations, the apical impulse is the PMI.** If you cannot find the apical impulse, ask the patient to exhale fully and stop breathing for a few seconds. When examining a woman, it may be helpful to displace the left breast upward or laterally as necessary, or ask her to do this for you.

Pathologic conditions such as right ventricular hypertrophy, a dilated pulmonary artery, or an aortic aneurysm may produce a different pulsation that is more prominent than the apex beat.

In *dextrocardia with situs inversus*, a rare congenital transposition of the heart, the heart is situated in the right chest cavity and generates a right-sided apical impulse. Use percussion to help locate the heart border, the liver, and stomach. In full *situs inversus totalis*, the heart, trilobed lung,

stomach, and spleen are on the right, and the liver and gallbladder are on the left.

If you cannot identify the apical impulse with the patient supine, ask the patient to roll partly onto the left side into the *left lateral decubitus* position. Palpate again, using the palmar surfaces of several fingers (Fig. 16-25). The apex beat is palpable in 25% to 40% of adults in the supine position and in 50% to 73% of adults in the left lateral decubitus position, especially those who are thin.⁵³

Locate two points: the intercostal spaces, usually the fifth or possibly the fourth, which give the vertical location, and the distance in centimeters from the *midclavicular line* (or *midsternal line*), which gives the horizontal location (Fig. 16-26). It is always best to describe the apical impulse in relation to the midsternal or midclavicular line, or the anterior axillary line if the apical impulse is displaced.

Obesity, a very muscular chest wall, or an increased AP diameter of the chest may obscure detection of the apical impulse.



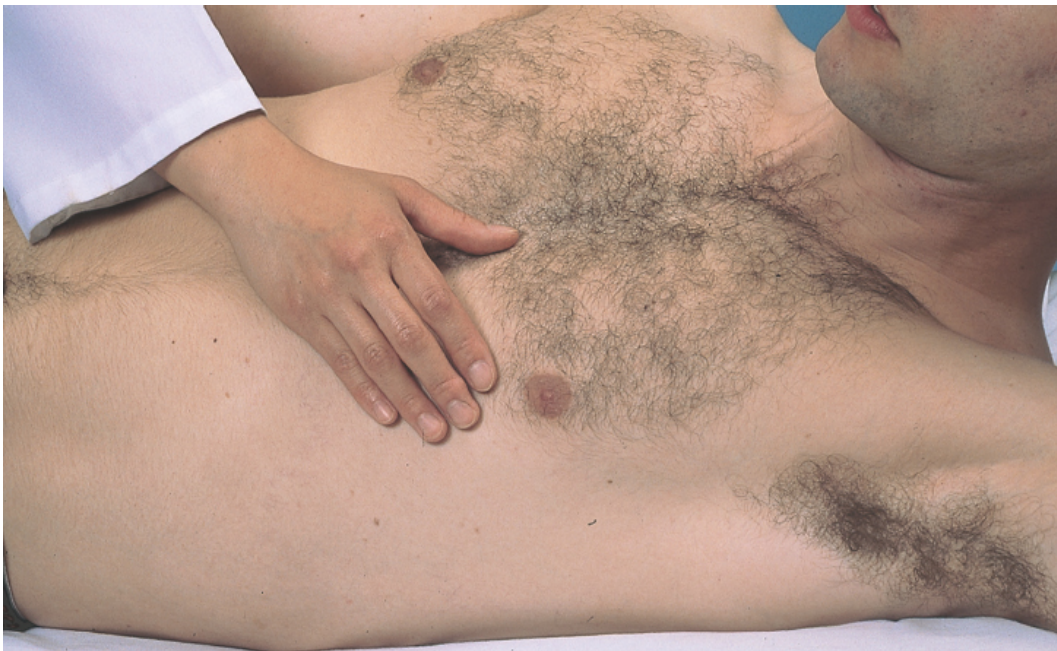

FIGURE 16-25. Palpating the apical impulse in the left lateral decubitus position.

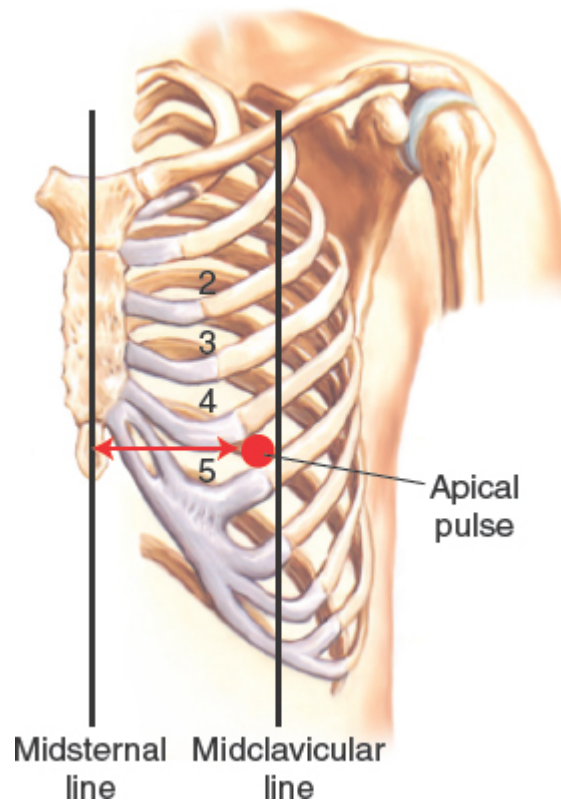

FIGURE 16-26. Describing the location of the PMI in relation to the midsternal or midclavicular lines.

Once you have found the apical impulse, make finer assessments with your fingertips, and then with one finger (Fig. 16-27). With experience, you will learn to palpate the apical impulse in most patients.

See Table 16-5, Variations and Abnormalities of the Ventricular Impulses, p. 547.

Pregnancy or a high left diaphragm may shift the apical impulse upward and to the left.

Lateral displacement toward the anterior axillary line from ventricular dilatation is seen in heart failure, cardiomyopathy, and ischemic heart disease as well as in thoracic deformities and mediastinal shift.

A markedly dilated failing heart may have a hypokinetic apical impulse displaced far to the left.

A large pericardial effusion may make the impulse undetectable.



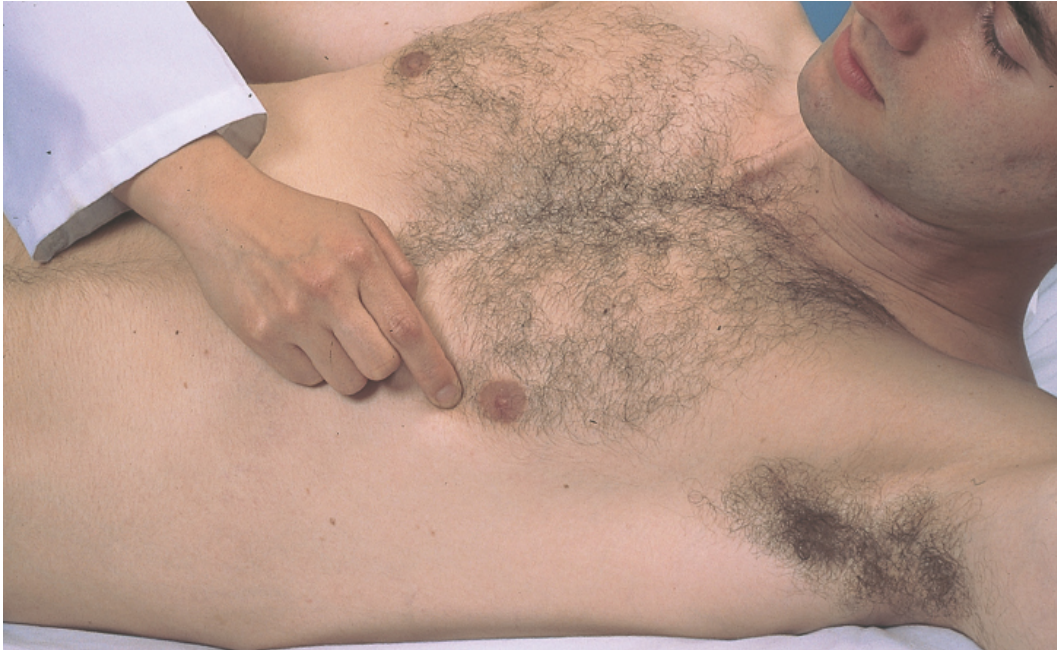

FIGURE 16-27. Palpating the apical impulse with one finger.

One descriptive feature of the apical impulse that may be helpful clinically is its *diameter* or *area*. In the supine patient, it usually measures less than 2.5 cm, about the size of a quarter, and occupies only one interspace. It may feel larger in the left lateral decubitus position.

A diffuse PMI (usually >3 cm) may indicate left ventricular enlargement.

Other characteristics that may be clinically useful are its *amplitude* and *duration*. Normally, its amplitude feels brisk and nonsustained (a tap).

If the PMI is forceful and terminates quickly (does not extend through systole), it is *hyperkinetic* and may occur in hypermetabolic states such as severe anemia, hyperthyroidism and also may occur in volume overload of the left ventricle from aortic regurgitation.

Right Ventricular Area. Now, palpate for the systolic impulse of the RV. With the patient supine and the head elevated to 30°, ask the patient to exhale and briefly stop breathing, then place the tips of your curved fingers in the left third, fourth, and fifth intercostal spaces (Fig. 16-28). If there is a

palpable impulse, assess its location, amplitude, and duration. In thin individuals, you may detect a brief systolic tap, especially when stroke volume is increased by conditions such as anxiety.

A sustained left parasternal movement beginning at S_1 points to pressure overload from pulmonary hypertension and pulmonic stenosis or the chronic ventricular volume overload of an atrial septal defect. A sustained movement later in systole can be seen in mitral regurgitation.



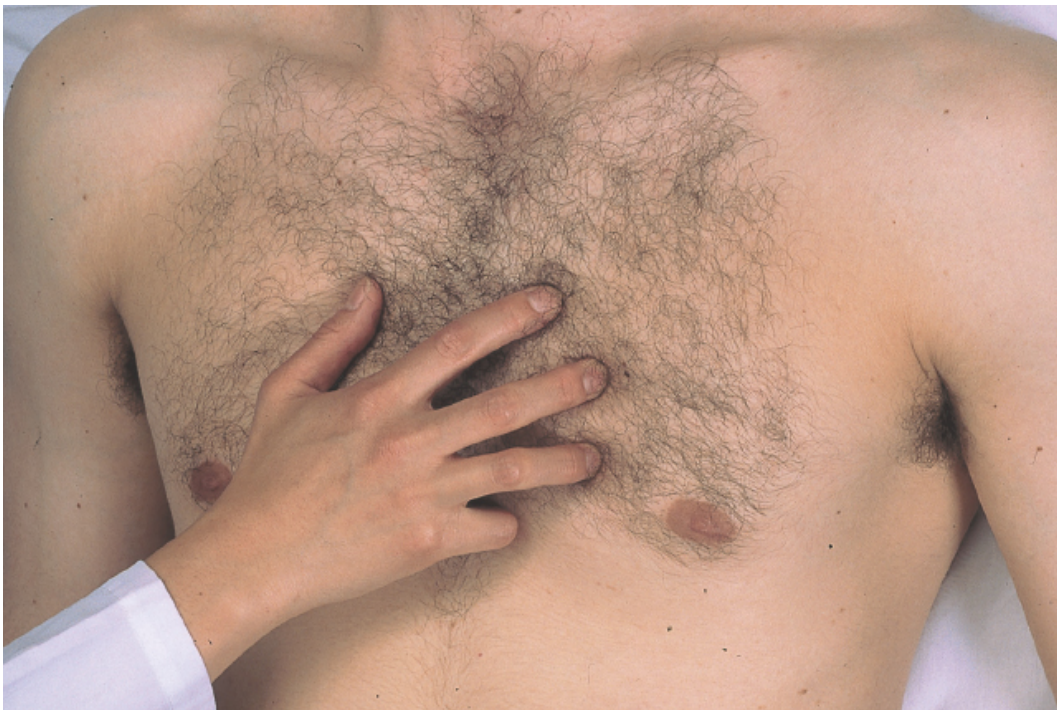

FIGURE 16-28. Palpating the right ventricular systolic impulse.

Occasionally, the diastolic movements of *right-sided* S_3 and S_4 are palpable in the left fourth and fifth intercostal spaces. Time them by auscultation or palpation of the carotid upstroke.

In patients with an increased AP diameter, ask the patient to inhale and briefly stop breathing and palpate for the RV in the *epigastric* or *subxiphoid area*.

In obstructive pulmonary disease, hyperinflation of the lungs may prevent palpation of the hypertrophied RV in the left parasternal

area. The RV impulse is readily palpated high in the epigastrium where heart sounds are also more audible.

Pulmonary Artery Area. This intercostal space overlies the *pulmonary artery*. As the patient holds expiration, inspect and palpate for pulmonary artery pulsations and transmitted heart sounds, especially if patients are excited or examined after exercise.

A prominent pulsation here often accompanies dilatation or increased flow in the pulmonary artery. A *palpable S₂*, also known as a “*pulmonary artery tap*,” points to increased pulmonary artery pressure from pulmonary hypertension.

Aortic Outflow Tract Area. This intercostal space overlies the aortic outflow tract. Search for pulsations and palpable heart sounds.

A pulsation in this area suggests a dilated or aneurysmal aorta.

Auscultation.

Auscultation of heart sounds and murmurs is a preeminent skill that leads directly to important clinical diagnoses (Box 16-7). Cardiac auscultation is the most widely used method of screening for valvular heart disease.⁵⁴ Review the six auscultatory areas in Figure 16-29, with the following caveats: (1) many authorities discourage designations such as “aortic area,” because murmurs may be loudest in other areas, and (2) these areas do not apply to patients with cardiac dilatation or hypertrophy, anomalies of the great vessels, or dextrocardia. Take advantage of the numerous programs for learning cardiac physiology and auscultation that can reinforce your growing clinical acumen and pursue the emerging literature that compares the effectiveness of different modes of learning these important skills.^{8–11}

Box 16-7. Appropriate Use of the Stethoscope for the Cardiac Examination

It is important to understand the uses of both the diaphragm and the bell.

- **The diaphragm.** The diaphragm is better for picking up the relatively high-pitched sounds of S₁ and S₂, the murmurs of aortic and mitral regurgitation, and pericardial friction rubs. Listen throughout the precordium with the diaphragm, pressing it firmly against the chest.

- **The bell.** The bell is more sensitive to the low-pitched sounds of S_3 and S_4 and the murmur of mitral stenosis. Apply the bell lightly, with just enough pressure to produce an air seal with its full rim. *Use the bell at the apex, then move medially along the lower sternal border.* Resting the heel of your hand on the chest like a fulcrum may help you to maintain light pressure.

Firm pressure on the bell can stretch the underlying skin and make it function more like the diaphragm. Low-pitched sounds like S_3 and S_4 may then disappear—an observation that can help identify them. In contrast, high-pitched sounds such as a midsystolic click, an ejection sound, or an OS will persist or get louder.

See Tools of the Trade, pp. 116–118, in Chapter 4, Physical Examination.

Heart sounds and murmurs that originate in the four valves radiate widely, as illustrated in Figure 16-30. Use anatomical location rather than valve area to describe your findings.

Throughout your examination, take your time at each of the six auscultatory areas. Concentrate on each of the events in the cardiac cycle, listening carefully to S_1 , then S_2 , then other sounds and murmurs occurring in systole and diastole. Techniques for assessing these events are described in the pages that follow.

Identifying Systole and Diastole. *Auscultate and identify S_1 and S_2 .* By carefully noting the intensities of S_1 and S_2 , you will confirm each of these sounds and thereby correctly identify *systole*, the interval between S_1 and S_2 , and *diastole*, the interval between S_2 and S_1 . The correct timing of systole and diastole is the fundamental prerequisite for identifying events in the cardiac cycle.

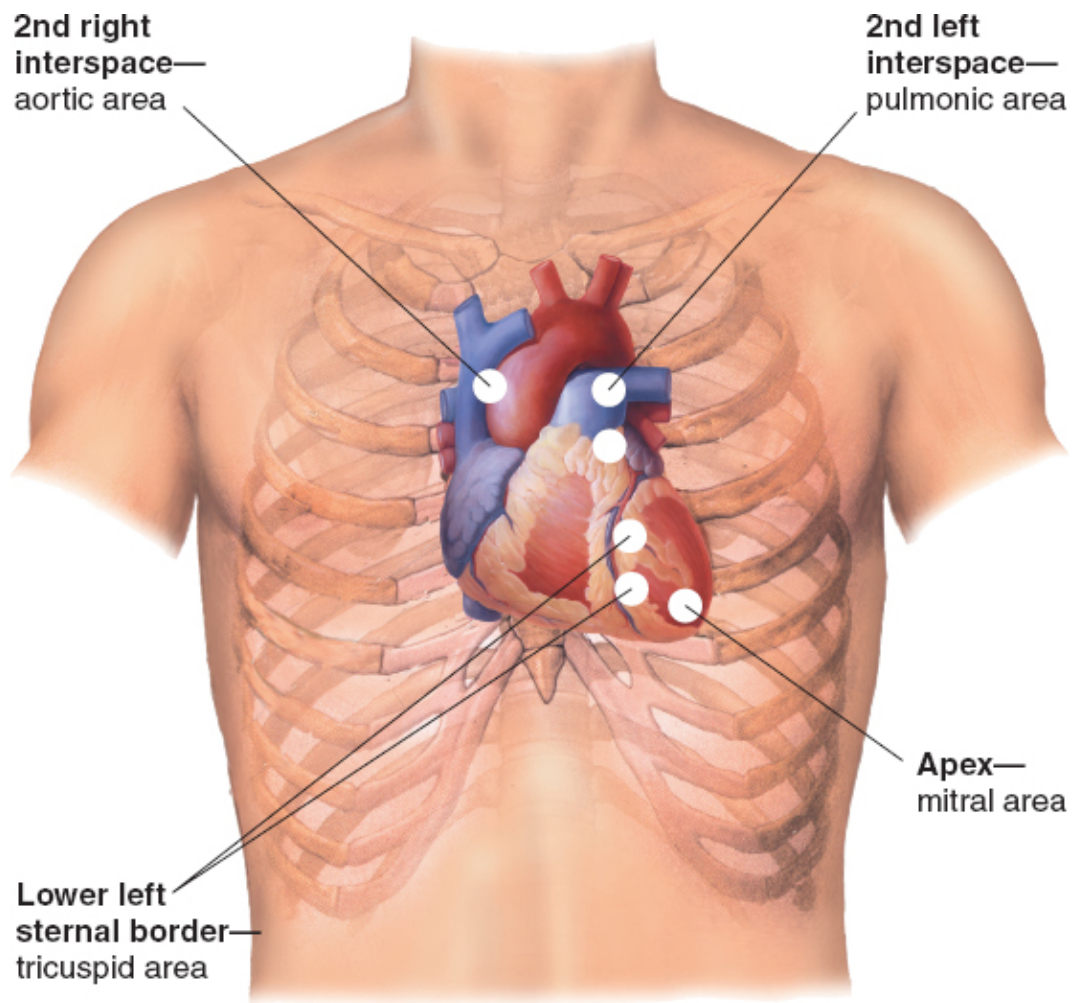

FIGURE 16-29. Auscultatory areas on the chest wall.

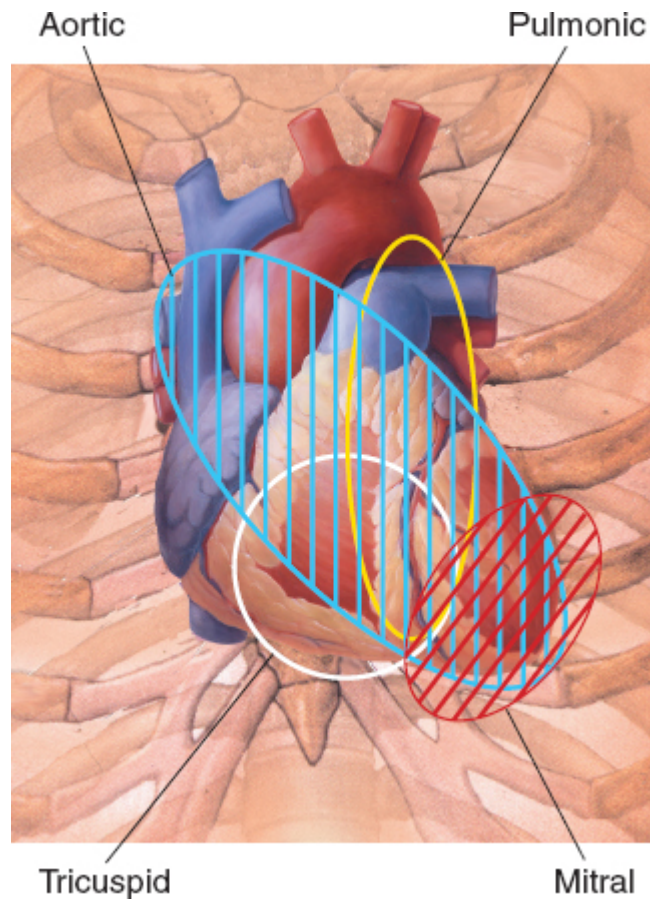

FIGURE 16-30. Radiation of heart sounds and murmurs.

To facilitate the correct identification of systole and diastole, as you auscultate the chest, palpate the right carotid artery in the lower third of the neck with your index and middle fingers—*S₁ falls just before the carotid upstroke and S₂ follows the carotid upstroke*. Be sure to compare the intensities of S₁ and S₂ as you move your stethoscope through the listening areas. At the *base*, you will note that S₂ is louder than S₁ and may split with respiration. At the *apex*, S₁ is usually louder than S₂ unless the PR interval is prolonged.

Pattern of Auscultation. In a quiet room, auscultate the heart with your stethoscope with the patient's head and upper chest elevated to 30°. Start at either the base or apex, listening first with the diaphragm, then with the bell. The examination *starts at the base. Following the base, “inch” your stethoscope to the apex*: with your stethoscope in the right second intercostal space close to the sternum, move along the left sternal border in each

intercostal space from the second through the fifth, and then toward the apex, making sure to auscultate in each of the six anatomic areas marked by the white circles in [Figure 16-29](#).

Some recommend *starting at the apex and moving to the base*: Move the stethoscope from the PMI medially to the left sternal border, superiorly to the second intercostal space, then across the sternum to the second intercostal space at the right sternal border. To clarify findings, “inch” the stethoscope in smaller increments as needed (see p. 521). Review the guides to auscultation in [Box 16-8](#) and learn the tips for identifying heart murmurs that follow in the next section.

Box 16-8. Auscultatory Sounds

Heart Sounds Guides to Auscultation

S₁	<ul style="list-style-type: none"> ■ Note its intensity and any apparent splitting. ■ S₁ splitting is a normal finding detectable along the lower left sternal border.
S₂	<ul style="list-style-type: none"> ■ Note its intensity.
Split S₂	<ul style="list-style-type: none"> ■ Listen for splitting of this sound in the second and third left intercostal spaces. Ask the patient to breathe quietly and then slightly more deeply than normal. ■ Does S₂ split into its two components, as it normally does? If not, ask the patient to (1) breathe a little more deeply, or (2) sit up. Listen again. ■ A thick chest wall may make the pulmonic component of S₂ inaudible. ■ <i>Width of split</i>. How wide is the split? It is normally quite narrow. ■ <i>Timing of split</i>. When in the respiratory cycle do you hear the split? It is normally heard late in inspiration. ■ Does the split disappear as it should, during exhalation? If not, listen again with the patient sitting up. ■ <i>Intensity of A₂ and P₂</i>. Compare the intensity of the two components, A₂ and P₂; A₂ is usually louder.
Extra Sounds in Systole	<ul style="list-style-type: none"> ■ These may include ejection sounds or systolic clicks. ■ Note their location, timing, intensity, and pitch, and variations with respiration.
Extra Sounds in Diastole	<ul style="list-style-type: none"> ■ Such as S₃, S₄, or an opening snap⁵⁵ ■ Note the location, timing, intensity, and pitch and variations with respiration. ■ An S₃ or S₄ in athletes is a normal finding.

Systolic and Diastolic Murmurs

- Murmurs are differentiated from S_1 , S_2 , and extra sounds by their longer duration.

See [Table 16-6](#), Variations in the First Heart Sound— S_1 , p. 548. Note that S_1 is louder at more rapid heart rates, and PR intervals are shorter.

See [Table 16-7](#), Variations in the Second Heart Sound— S_2 , p. 549.

When either A_2 or P_2 is absent, as in aortic or pulmonic valve disease, S_2 is persistently single.

Expiratory splitting suggests a valvular abnormality (p. 495).

Persistent splitting results from delayed closure of the pulmonic valve or early closure of the aortic valve.

A loud P_2 points to pulmonary hypertension.

The systolic click of mitral valve prolapse is the most common extra sound. See [Table 16-8](#), Extra Heart Sounds in Systole, p. 550.

See [Table 16-9](#), Extra Heart Sounds in Diastole, p. 551.

See [Table 16-10](#), Midsystolic Murmurs, pp. 552–553; [Table 16-11](#), Pansystolic (Holosystolic) Murmurs, p. 554; and [Table 16-12](#), Diastolic Murmurs, p. 555.

Identifying Heart Murmurs. Correctly identifying heart murmurs is a diagnostic challenge. A systematic approach; thorough understanding of cardiac anatomy and physiology; and, above all, your dedication to the practice and mastery of techniques of examination, will lead to your success. Whenever possible, compare your findings with those of an experienced clinician to improve your clinical acumen. Review the tips for identifying heart murmurs in [Box 16-9](#), then carefully study the subsequent sections on the timing, shape, location, radiation, intensity, pitch, and quality of heart murmurs for more details.⁵⁶ Study the tables at the end of the chapter to further expand your skills. Reinforce your learning by listening to heart sound

recordings, which can increase accurate identification of heart murmurs (and generally transfers to actual patients).^{8–10}

Box 16-9. Tips for Identifying Heart Murmurs

- Time the murmur—is it in systole or diastole? What is its duration?
- Locate where on the precordium the murmur is loudest—at the base, along the sternal border, at the apex? Does it radiate?
- Conduct any necessary maneuvers, such as having the patient lean forward and exhale or turn to the left lateral decubitus position to accentuate the murmurs.
 - Ask the patient to roll into the left lateral decubitus position, which brings the LV closer to the chest wall. Place the bell of your stethoscope lightly on the apical impulse (Fig. 16-31).
 - Ask the patient to *sit up, lean forward, exhale completely, and briefly stop breathing after expiration*. Pressing the diaphragm of your stethoscope on the chest, listen along the left sternal border and at the apex, pausing periodically so the patient may breathe (Fig. 16-32).
- Determine the shape of the murmur—for example, is it crescendo or decrescendo, is it holosystolic?
- Grade the intensity of the murmur from 1 to 6 (systolic) or 1 to 4 (diastolic) and determine its pitch (high, medium, or low) and quality (blowing, harsh, rumbling, or musical).
- Identify associated features such as the quality of S₁ and S₂; the presence of extra sounds such as S₃, S₄, or an OS; or the presence of additional murmurs.
- Be sure you are listening in a quiet room!

Timing of Murmur. First decide if you are hearing a *systolic murmur*, falling between S₁ and S₂ (Box 16-10), or a *diastolic murmur*, falling between S₂ and S₁ (Box 16-11). Box 16-12 shows continuous murmurs, and Box 16-13 shows murmur shapes. Palpating the carotid pulse as you listen can help you with timing. Murmurs that coincide with the carotid upstroke are systolic.

Diastolic murmurs usually represent valvular heart disease. Systolic murmurs point to valvular disease but can be physiologic flow murmurs arising from normal heart valves.



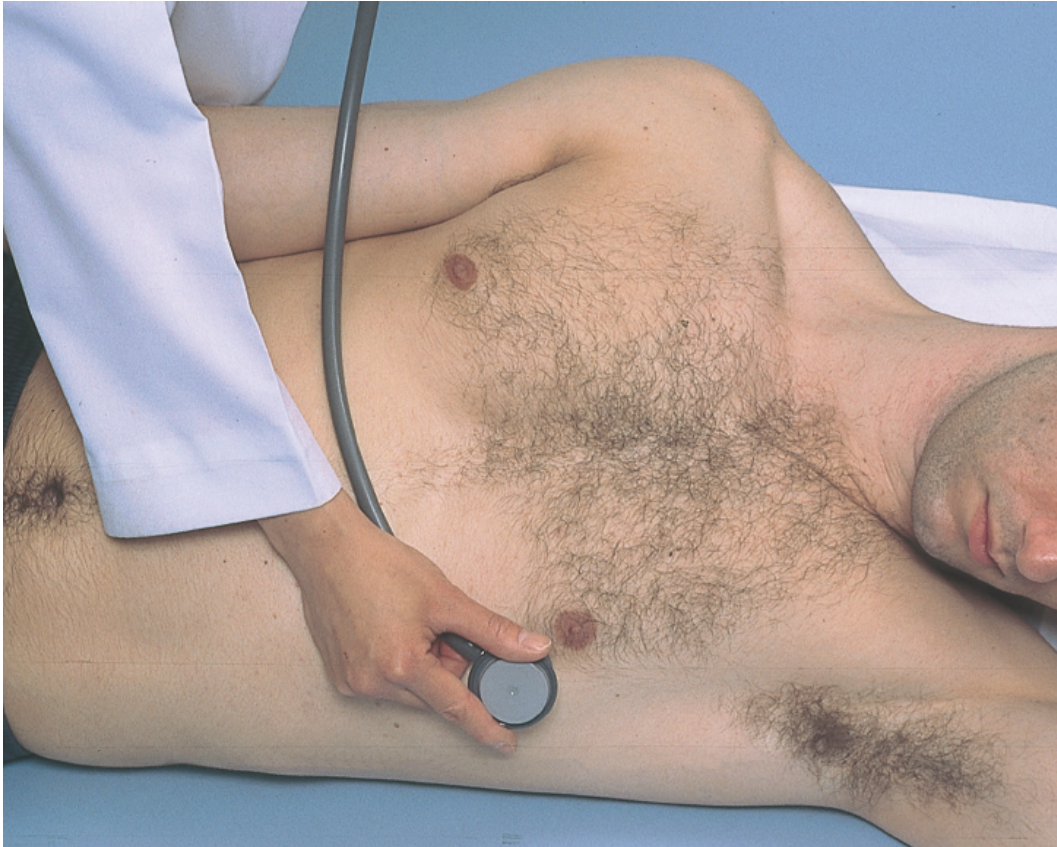

FIGURE 16-31. Auscultating for mitral stenosis in the left lateral decubitus position.

This position accentuates a left-sided S_3 and S_4 and mitral murmurs, especially mitral stenosis. Otherwise, you may miss these important findings.



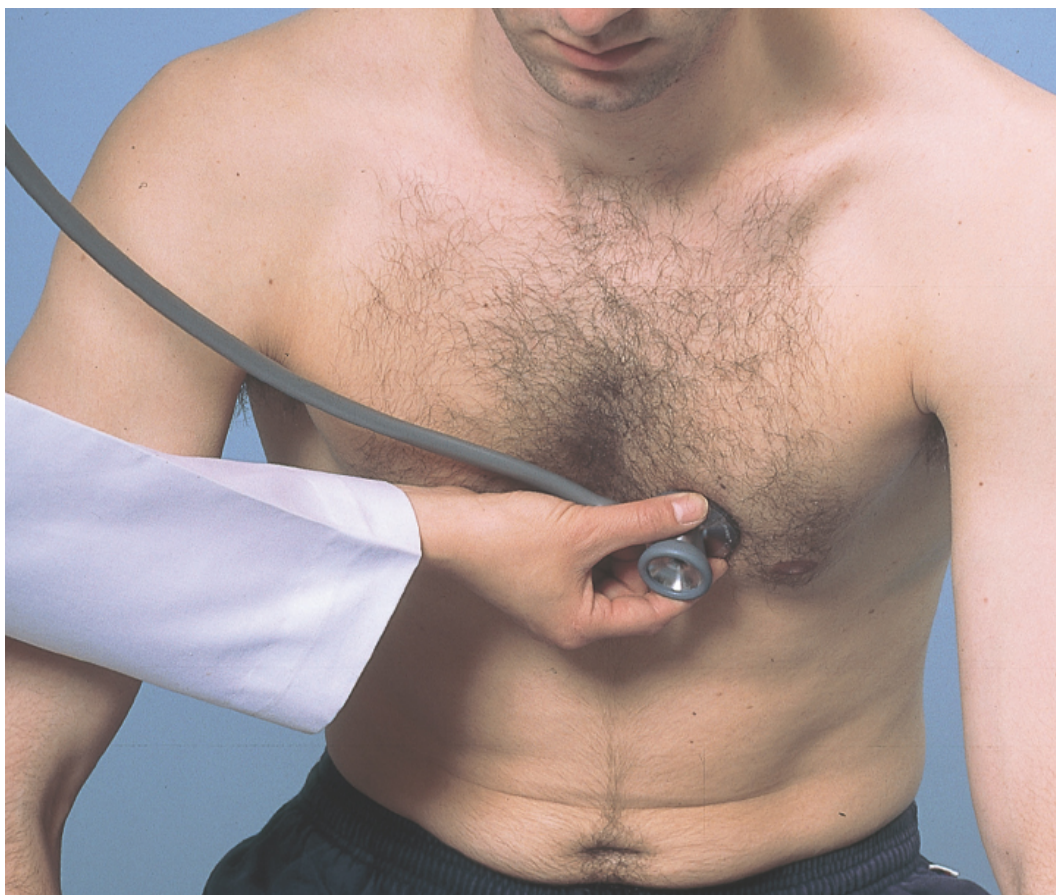

FIGURE 16-32. Auscultating for aortic regurgitation with the patient leaning forward.

You may easily miss the soft diastolic decrescendo murmur of aortic regurgitation unless you listen at this position.

Box 16-10. Systolic Murmurs

Systolic murmurs are typically *midsystolic* or *pansystolic*. Midsystolic murmurs can be *functional murmurs*; these are typically short midsystolic murmurs that decrease in intensity with maneuvers that reduce left ventricular volume, such as standing, sitting up, and straining during the Valsalva maneuver. These murmurs are often heard in healthy patients and are not pathologic. Early systolic murmurs are uncommon and are not depicted below.



Midsystolic murmur: Begins after S_1 and stops before S_2 . Brief gaps are audible between the murmur and the heart sounds. Listen carefully for the gap just before S_2 , which is more readily detected and, if present, usually confirms the murmur as midsystolic, not pansystolic.



Pansystolic (holosystolic) murmur: Starts with S_1 and stops at S_2 , without a gap between murmur and heart sounds.



Late systolic murmur: Usually starts in mid- or late systole and persists up to S_2 .

Murmurs detected during pregnancy should be promptly evaluated for possible risk to the mother and fetus, especially those of aortic stenosis or pulmonary hypertension.⁵⁷

Midsystolic murmurs typically arise from blood flow across the semilunar (aortic and pulmonic) valves. See Table 16-10, Midsystolic Murmurs, pp. 552–553.

Pansystolic murmurs often occur with regurgitant (backward) flow across the AV valves. See Table 16-11, Pansystolic (Holosystolic) Murmurs, p. 554.

This is the murmur of mitral valve prolapse and is often, but not always, preceded by a systolic click (see p. 528); the murmur of mitral regurgitation may also be late systolic.

Box 16-11. Diastolic Murmurs

Diastolic murmurs may be early diastolic, middiastolic, or late diastolic.



Early diastolic murmur: Starts immediately after S_2 , without a discernible gap, then usually fades into silence before the next S_1 .



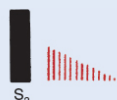

Middiastolic murmur: Starts a short time after S_2 . It may fade away, as illustrated, or merge into a late diastolic murmur.



Late diastolic (presystolic) murmur: Starts late in diastole and typically continues up to S_1 .

Middiastolic and presystolic murmurs reflect turbulent flow across the AV valves. See Table 16-12, Diastolic Murmurs, p. 555.

Early diastolic murmurs typically reflect regurgitant flow across incompetent semilunar valves.

Box 16-12. Continuous Murmurs

Some congenital and clinical conditions produce continuous murmurs.



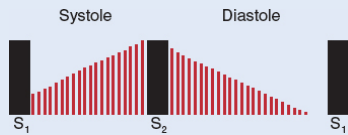

Continuous murmur: Begins in systole and extends into all or part of diastole (but is not necessarily uniform throughout).⁵⁶

Congenital patent ductus arteriosus and AV fistulas, common in dialysis patients, produce continuous murmurs that are nonvalvular in origin. Venous hums and pericardial friction rubs also have both systolic and diastolic components. See [Table 16-13, Cardiovascular Sounds with Both Systolic and Diastolic Components](#), p. 556.

Shape of Murmur. The shape or configuration of a murmur is determined by its intensity over time.

Box 16-13. Murmur Shapes



Crescendo murmur: Grows louder.



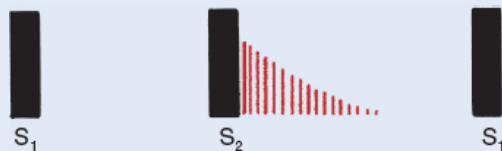

Decrescendo murmur: Grows softer.



Crescendo-decrescendo murmur: First rises in intensity, then falls.



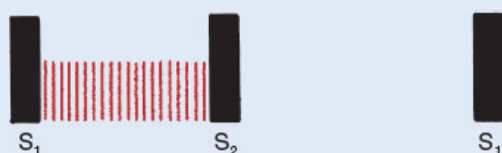

Plateau murmur: Has the same intensity throughout.

Note the presystolic murmur of mitral stenosis in normal sinus rhythm.

Note the early diastolic murmur of aortic regurgitation.

Listen for the midsystolic murmur of aortic stenosis and innocent flow murmurs.

Note the pansystolic murmur of mitral regurgitation.

Intensity and Grade. Intensity is usually graded on an objective scale and expressed as a fraction. The *numerator* describes the intensity of the murmur wherever it is loudest; the *denominator* indicates the scale you are using. Intensity is influenced by the thickness of the chest wall and the presence of intervening tissue.

An identical degree of turbulence would cause a louder murmur in a thin person than in a very muscular or obese person. Emphysematous lungs may diminish the intensity of murmurs.

Grade systolic murmurs using the six-point scale in Box 16-14 (the Levine grading system).^{58,59} Note that grades 4 through 6 require the added presence of a palpable thrill. Grade diastolic murmurs using the four-point scale in Box 16-15. A different scale is used by convention for diastolic murmurs as they are not commonly associated with a palpable thrill.⁶⁰

For maneuvers, see Special Techniques, pp. 528–529.

Box 16-14. Gradations of Systolic Murmurs

Grade	Description
Grade 1/6	Softer in volume than S ₁ and S ₂ , very faint
Grade 2/6	Equal in volume to S ₁ and S ₂ , quiet, but heard immediately
Grade 3/6	Louder in volume than S ₁ and S ₂ , moderately loud
Grade 4/6	Louder in volume than S ₁ and S ₂ , with <i>palpable thrill</i>

Grade 5/6	Louder in volume than S ₁ and S ₂ , with <i>thrill</i> ; may be heard when the stethoscope is partly off the chest
Grade 6/6	Louder in volume than S ₁ and S ₂ , with <i>thrill</i> ; may be heard with stethoscope entirely off the chest

Box 16-15. Gradations of Diastolic Murmurs

Grade	Description
Grade 1/4	Barely audible
Grade 2/4	Faint but immediately audible
Grade 3/4	Easily heard
Grade 4/4	Very loud

Location of Maximal Intensity and Its Radiation/Transmission. This is determined by the site where the murmur originates. Find the location by exploring the area where you hear the murmur. Describe where you hear it best in terms of the intercostal space and its proximity to the sternum, the apex, or its measured distance from the midclavicular, midsternal, or one of the axillary lines.

For example, a murmur best heard in the second right intercostal space often originates at or near the aortic valve.

This reflects not only the site of origin but also the intensity of the murmur, the direction of blood flow, and bone conduction in the thorax. Explore the area around a murmur and determine where else you can hear it.

The murmur of aortic stenosis often radiates to the neck in the direction of arterial flow, especially on the right side. In mitral regurgitation, the murmur often radiates to the axilla, supporting transmission by bone conduction.^{61,62}

Pitch of Murmur. This is categorized as high, medium, or low.

A fully described murmur might be: a “medium-pitched, grade 2/4, blowing decrescendo diastolic murmur, best heard in the

fourth left intercostal space, with radiation to the apex” (aortic regurgitation).

Quality of Murmur. This is described in terms such as blowing, harsh, rumbling, and musical.

Right-sided heart murmurs generally increase with inspiration; left-sided murmurs generally increase with expiration.⁵⁴

SPECIAL TECHNIQUES: BEDSIDE MANEUVERS TO IDENTIFY MURMURS AND HEART FAILURE

Box 16-16 summarizes these maneuvers.

Box 16-16. Bedside Maneuvers to Identify Systolic Murmurs

Maneuver	Cardiovascular Effect	Effect on Systolic Sounds and Murmurs		
		Mitral Valve Prolapse	Hypertrophic Cardiomyopathy	Aortic Stenosis
Squatting; Valsalva: Release Phase	Increased left ventricular volume from ↑ venous return to heart	↓ prolapse of mitral valve	↓ outflow obstruction	↑ blood volume ejected into aorta
	Increased vascular tone: ↑ arterial blood pressure; ↑ peripheral vascular resistance	Delay of click and murmur shortens	↓ intensity of murmur	↑ intensity of murmur
Standing; Valsalva: Strain Phase	Decreased left ventricular volume from ↓ venous return to heart	↑ prolapse of mitral valve	↑ outflow obstruction	↓ blood volume ejected into aorta
	Decreased vascular tone: ↓ arterial blood pressure	Click moves earlier in systole and murmur lengthens	↑ intensity of murmur	↓ intensity of murmur

Standing and Squatting

When a person is *standing up*, venous return to the heart decreases, as does peripheral vascular resistance. Arterial blood pressure, stroke volume, and the volume of blood in the LV all decline. With *squatting*, vascular and

volume changes occur in the opposite direction. These maneuvers help (1) to identify a prolapsed mitral valve and (2) to distinguish hypertrophic cardiomyopathy from aortic stenosis.

The murmur of **hypertrophic obstructive cardiomyopathy** is distinguished from all other murmurs by an increase in intensity during squatting-to-standing action (95% sensitivity, 84% specificity) and by a decrease in intensity during standing-to-squatting action (95% sensitivity, 85% specificity).⁶³

Secure the patient's gown so that it will not interfere with your examination and prepare for prompt auscultation. Instruct the patient to squat next to the examining table and hold on to it for balance. Listen to the heart with the patient in the squatting position and again in the standing position.

Valsalva Maneuver

The **Valsalva maneuver** involves forcible exhalation against a closed glottis after full inspiration, causing increased intrathoracic pressure. The normal systolic blood pressure response follows four phases: (1) transient increase during onset of the "strain" phase when the patient bears down, due to increased intrathoracic pressure; (2) sharp decrease to below baseline as the "strain" phase is maintained, due to decreased venous return; (3) further acute drop of both blood pressure and left ventricular volume during the "release" phase, due to decreased intrathoracic pressure; and (4) "overshoot" increased blood pressure, due to reflex sympathetic activation and increased stroke volume.^{64,65} This maneuver has several uses at the bedside.

To distinguish the murmur of *hypertrophic cardiomyopathy*, ask the supine patient to "bear down, like straining during a bowel movement." Alternatively, place one hand on the patient's midabdomen and ask the patient to push against it. With your other hand, place your stethoscope on the patient's chest and listen at the lower left sternal border.

The murmur of hypertrophic cardiomyopathy is the only systolic murmur that increases during the "strain phase" of the Valsalva

maneuver due to increased outflow tract obstruction (65% sensitivity, 96% specificity).⁷⁰

The Valsalva maneuver can also identify *heart failure* and *pulmonary hypertension*. Inflate the blood pressure cuff to 15 mm Hg greater than the systolic blood pressure and ask the patient to perform the Valsalva maneuver for 10 seconds, then resume normal respiration. Keep the cuff pressure locked at 15 mm Hg above the baseline systolic pressure during the entire maneuver and for 30 seconds afterward. Listen for Korotkoff sounds over the brachial artery throughout. Typically, only phases 2 and 4 are significant, since phases 1 and 3 are too short for clinical detection. *In healthy patients, phase 2, the “strain” phase, is silent; Korotkoff sounds are heard after straining is released during phase 4.*

In patients with severe heart failure, blood pressure remains elevated and there are Korotkoff sounds during the phase 2 strain phase, but not during phase 4 release, termed “*the square wave*” response. This response is highly correlated with volume overload and elevated left ventricular end-diastolic pressure and pulmonary capillary wedge pressure, in some studies outperforming brain natriuretic peptide.^{64,65}

Isometric Handgrip

Isometric handgrip increases the systolic murmurs of mitral regurgitation, pulmonic stenosis, and ventricular septal defect as well as the diastolic murmurs of aortic regurgitation and mitral stenosis.^{54,63}

Transient Arterial Occlusion

Transient compression of both arms by bilateral blood pressure cuff inflation to 20 mm Hg greater than peak systolic blood pressure augments the murmurs of mitral regurgitation, aortic regurgitation, and ventricular septal defect.^{54,63}

The murmurs of mitral regurgitation and ventricular septal defect could be differentiated from other systolic murmurs by augmentation of their intensity with handgrip (68% sensitivity,

92% specificity) and during transient arterial occlusion (78% sensitivity, 100% specificity).⁶³

RECORDING YOUR FINDINGS

Note that initially you may use sentences to describe your findings; later you will use phrases. The style below contains phrases appropriate for most write-ups.

Recording the Cardiovascular Examination

“The JVP is 3 cm above the sternal angle with the head of bed elevated to 30°. Carotid upstrokes are brisk, without bruits. The PMI is tapping, 1 cm lateral to the midclavicular line in the fifth intercostal space. Crisp S₁ and S₂. At the base, S₂ is louder than S₁ with physiologic split of A₂ > P₂. At the apex, S₁ is louder than S₂. There are no murmurs or extra sounds.”

OR

“The JVP is 5 cm above the sternal angle with the head of bed elevated to 50°. Carotid upstrokes are brisk; a bruit is heard over the left carotid artery. The PMI is diffuse, 3 cm in diameter, palpated at the anterior axillary line in the fifth and sixth intercostal spaces. S₁ and S₂ are soft. S₃ is present at the apex. High-pitched harsh 2/6 holosystolic murmur best heard at the apex, radiating to the axilla.”

These findings suggest heart failure with volume overload with possible left carotid occlusion and mitral regurgitation.^{11,48,66,67}

HEALTH PROMOTION AND COUNSELING: EVIDENCE AND RECOMMENDATIONS

Important Topics for Health Promotion and Counseling

- Challenges of cardiovascular disease prevention
- Health disparities in cardiovascular disease
- Assessing cardiovascular disease risk factors
 - *Step 1:* Screen for individual cardiovascular disease risk factors
 - *Step 2:* Calculate 10-year and lifetime global cardiovascular disease risk using a web-based calculator
 - *Step 3:* Address individual risk factors—hypertension, diabetes, dyslipidemias, metabolic syndrome, smoking, family history, and obesity
- Promoting lifestyle changes and risk factor modification (See [Chapter 6](#), Health Maintenance and Screening, pp. 538–539.)

Cardiovascular disease (CVD), including hypertension (which accounts for the vast majority of diagnoses), CHD, heart failure, and stroke, is the leading global cause of death and is expected to account for >23.6 million deaths by 2030.⁶⁸ CVD is the leading cause of death in the United States, accounting for almost 850,000 deaths in 2015. CVD death rates have been declining due to both reduction in cardiovascular risk factors, or *primary prevention*, and improvements in *tertiary prevention*—treatments following clinical CVD events, such as heart attack and stroke. However, CVD still accounts for about one of every three deaths in the United States, and obesity, diabetes, dyslipidemia, hypertension, physical inactivity, and tobacco abuse present important barriers to achieving greater reductions in the burden of CVD.

See discussion on Stroke Prevention in [Chapter 24](#), Nervous System, pp. 904–905.

Health promotion to prevent CVD includes screening for and addressing important risk factors, knowledge of evidence-based guidelines and interventions, and acquisition of interviewing and counseling skills that

nurture healthier lifestyles and behaviors. As emerging clinicians, your task is threefold:

See discussion of Promoting Lifestyle Modification, pp. 172–175 in Chapter 6, Health Maintenance and Screening, and Chapter 2, Interviewing, Communication, and Interpersonal Skills, p. 58, for discussion of motivational interviewing.

1. To understand the epidemiology of CVD
2. To identify modifiable CVD risk factors
3. To help patients reduce CVD risk by adopting lifestyle changes and by taking appropriate pharmacologic treatments

Challenges of Cardiovascular Disease Prevention

New studies continually refine our understanding of the epidemiology of CVD and provide evidence-based guidance for preventive interventions. Many CVDs share common risk factors, and major professional societies of related disciplines are now issuing joint guidelines. As a result, screening guidelines are becoming more complex as approaches to specific risk groups become more customized. For example, recommendations for prescribing statins for primary prevention are based on gender, age, cholesterol levels, blood pressure, and the presence of risk factors such as smoking and diabetes.⁶⁹ Increasingly, clinicians are urged to engage patients in shared decision making, helping them make informed personalized decisions about preventive interventions that can have both benefits and harms. As an aid to decision making, online calculators are available for rapidly assessing risk for CHD and stroke.

The Health Promotion and Counseling section provides an *approach* to screening and prevention, but you should review the detailed reports listed in Box 16-17 for a deeper understanding of the evidence base behind recent recommendations.

Box 16-17. Key Reports on Cardiovascular Health and Risk Assessment

- Heart disease and stroke statistics—2018 update: a report from the American Heart Association (AHA).⁶⁸ *Updated annually.*
- 2013 American College of Cardiology (ACC)/AHA guideline on the assessment of cardiovascular risk: a report of the ACC/AHA Task Force on Practice Guidelines.⁷⁰
- Effectiveness-based guidelines for the prevention of CVD in women—2011 update: a guideline from the AHA.⁷¹
- Clinical practice guidelines for the management of hypertension in the community: a statement by the American Society of Hypertension and the International Society of Hypertension.⁷²
- Guidelines for the primary prevention of stroke. A guideline for healthcare professionals from the AHA/American Stroke Association 2014.⁷³
- Guidelines for the prevention of stroke in women: a statement for healthcare professionals from the American Heart Association/American Stroke Association.⁷⁴
- American Diabetes Association. Standards of medical care in diabetes—2018.⁷⁵ *Updated annually.*
- 2017 ACC/AHA/AAPA/ABC/ACPM/AGS/APhA/ASH/ASPC/NMA/PCNA Guideline for the Prevention, Detection, Evaluation, and Management of High Blood Pressure in Adults: Executive Summary: A Report of the American College of Cardiology/American Heart Association Task Force on Clinical Practice Guidelines.⁷⁶
- 2018 AHA/ACC/AACVPR/AAPA/ABC/ACPM/ADA/AGS/APhA/ASPC/NLA/PCNA guideline on the management of blood cholesterol: a report of the American College of Cardiology/American Heart Association Task Force on Clinical Practice Guidelines.⁶⁹

Challenge of Risk Factor Reduction.

The American Heart Association (AHA) promotes the concept of “*ideal cardiovascular health*,” defined as the absence of clinically manifest CVD and the simultaneous presence of optimal levels of seven health metrics.⁷⁷

- Health behaviors
 - Body mass index <25 kg/m²
 - Not smoking
 - Being physically active
 - Following a healthy diet
- Health factors
 - Untreated total cholesterol <200 mg/dL
 - Blood pressure <120/<80 mm Hg
 - Fasting blood glucose <100 mg/dL

Based on 2014 data, substantial portions of the United States population fail to reach ideal cardiovascular health. Among U.S. adults age ≥20 years, the age-standardized prevalence of ideal levels of cardiovascular health

behaviors and factors ranges widely: for the healthy diet score—0.4%; weight—30%; blood pressure—45%; physical activity—37%; cholesterol—50%; fasting glucose—61%; and never smoked or stopped smoking for more than 12 months—77%. The majority of U.S. adults have two, three, or four criteria at ideal levels of cardiovascular health. Approximately 17% of U.S. adults meet five or more criteria, 4% meet six or more criteria, and virtually none meet seven criteria at ideal levels.⁶⁸

Health Disparities in Cardiovascular Disease

CVD manifests differently in certain population groups. This may be due to biologic differences, but also because management of CVD risk factors and disease may differ across populations due to socioeconomic, environmental, behavioral, and cultural factors.⁷⁸

Sex and Gender Disparities.

Women have become increasingly aware that CVD is their leading cause of death.⁷⁰ Improved CVD prevention and treatment efforts for women have led to dramatic decreases in the age-adjusted mortality rates for CHD—a decrease of nearly two-thirds between 1980 and 2000.⁷⁹ Nonetheless, in the 2011 Guideline for the Prevention of Cardiovascular Disease in Women, the AHA cautioned that “reversing a trend of the past four decades, CHD death rates in U.S. women 35 to 54 years of age now actually appear to be increasing,” which the AHA attributed to the effects of obesity.⁴ Men’s cardiovascular risk scores have improved more than women’s in recent years, though the prevalence of diabetes has increased in both sexes.⁶⁸ The statistics in Box 16-18 illuminate concerning issues for cardiovascular health in women.

Box 16-18. Cardiovascular Disease in U.S. Women^{68,71}

- Cardiovascular disease is the leading cause of death in women, although only 56% of women surveyed in 2012 were aware of that fact.
- About two-thirds of all U.S. women are now overweight or obese, contributing to the epidemic of type 2 diabetes and increasing risks for MI and stroke.
- Women account for nearly 60% of stroke deaths in the United States and have a higher lifetime risk of stroke than men. Stroke risk increases with age, and women have a greater life expectancy than men. Women also have a lower awareness of heart disease and stroke symptoms.

- Women have unique risk factors for stroke: pregnancy, hormone therapy, early menopause, and preeclampsia. Women are more likely than men to have risk factors of atrial fibrillation, migraine with aura, obesity, and metabolic syndrome. Atrial fibrillation, which increases stroke risk fivefold in women, is often asymptomatic and undetected.⁷

Racial and Ethnic Disparities.

CHD death rates show marked ethnic disparities. In 2015, the CHD death rate among black women was 21% higher than in white women and 55% higher than in Hispanic women.¹ The CHD death rate among black men was 7% higher than in white men and 49% higher than in Hispanic men. Selected racial disparities in disease prevalence and risk factors are shown in [Box 16-19](#).

Box 16-19. Cardiovascular Diseases and Risk Factors: Prevalence in U.S. White and Black Adults, 2011–2014^{68,80}

	Men		Women	
	White (%)	Black (%)	White (%)	Black (%)
Total Cardiovascular Disease	38	46	35	48
Coronary Heart Disease	8	7	5	6
Hypertension $\geq 140/90$ mm Hg	35	45	32	46
Stroke	2	4	3	4
Diabetes (Physician Diagnosed)	8	14	7	14
Overweight/Obesity	73	69	64	82
Cholesterol ≥ 200 mg/dL	37	33	43	36
Current cigarette smoking	18	20	16	14
Physical Activity (Meeting Federal Aerobic Guidelines)	55	50	51	35

Screening for Cardiovascular Risk Factors

Heart disease has “a long asymptomatic latent period,” and about half of all coronary deaths occur without previous warning signs or cardiac diagnoses.¹⁴ Consequently, clinicians are encouraged to assess *lifetime risk* in asymptomatic patients, possibly beginning as early as age 20 years. Earlier risk assessment may lead to more timely interventions to lower the burden of CVD.

Step 1: Screen for Individual CV Risk Factors.

Begin routine screening at 20 years for individual risk factors and for any family history of premature heart disease (age <55 years in first-degree male relatives and age <65 years in first-degree female relatives). Recommended screenings are listed in [Box 16-20](#).

Box 16-20. Screening for Major Cardiovascular Risk Factors

Risk Factor	Screening Recommendation	Goal
Family history of premature CVD⁸¹	Ask about family history	Estimate CVD risk
Cigarette smoking⁸²	Ask about tobacco use	Cessation or continued abstinence
Unhealthy diet^{83,84}	Ask about diet	Improved overall eating pattern
Physical inactivity^{85,86}	Ask about physical activity	30 minutes moderate intensity exercise five times weekly
Obesity^{11,18}	Estimate BMI and/or measure waist circumference	BMI ≤ 25 kg/m ² ; waist circumference: ≤ 40 in for men, ≤ 35 in for women
Hypertension⁷⁶	Measure blood pressure	<130/80 mm Hg for adults
Dyslipidemias^{69,87}	Obtain baseline fasting lipids at age 21. Measure fasting lipids in average risk adults every 5 years from ages 40 to 75	Initiate statin therapy if meeting ACC/AHA guidelines
Diabetes⁷⁴	Check hemoglobin A1c or fasting glucose every 3 years (if normal) beginning at age 45 years; more frequently at any age if with risk factors	Prevent/delay diabetes for those with HbA1c of 5.7%–6.4%
Atrial fibrillation⁸⁹	Assess heart rhythm	Identify and treat atrial fibrillation

Step 2: Calculate 10-Year and Lifetime Global CVD Risk Using a Web-Based Calculator.

Use the global CVD risk calculators shown in [Box 16-21](#) to establish 10-year and lifetime risk for patients ages 40 to 79 years. Unfortunately, there is insufficient data to reliably predict risk for those <40 or >79 years of age.

The risk estimates, which incorporate age, sex, smoking history, total cholesterol level, high-density lipoprotein (HDL) cholesterol level, systolic blood pressure, antihypertensive therapy, and diabetes, are based on pooled data from population-based studies. [The primary use of these risk estimates is to support and facilitate important clinician–patient discussions regarding risk reduction.](#)

Box 16-21. Selected Web-Based Global CVD Risk Calculators

American College of
Cardiology/American Heart Association

<http://www.cvriskcalculator.com>

American College of Cardiology

<http://tools.acc.org/ASCVD-Risk-Estimator-Plus/#!/calculate/estimate>

The new calculators provide sex and race/ethnicity (white and black)–specific risk estimates for a first MI, CHD death, or fatal or nonfatal stroke. It is important to note that these estimates may *underestimate* for persons from other racial/ethnic groups, especially Native Americans, some Asian Americans (e.g., of South Asian ancestry), some Hispanics (e.g., Puerto Ricans) and may *overestimate* the risk for others, including Asian Americans (e.g., of East Asian ancestry) and some Hispanics (e.g., Mexican Americans).⁹⁰ A revised calculator, which used more recent data and newer statistical methods, improved on the accuracy of the ACC/AHA CVD risk calculator.²¹ Regardless, the risk prediction information should be integrated in the context of other considerations, including recommended lifestyle interventions, patient preferences for taking medications, potential adverse drug reactions or interactions, and the likelihood of successfully intervening for a particular patient.

Step 3: Address Individual Risk Factors—Hypertension, Diabetes, Dyslipidemias, Metabolic Syndrome, Smoking, Family History, and Obesity.

Approximately 80% of CVDs can be prevented through not smoking, eating a healthy diet, engaging in regular physical activity, maintaining a healthy weight, and controlling high blood pressure, diabetes, and elevated lipid levels.⁶⁸

Hypertension. According to the 2017 ACC/AHA guideline, about 46% of U.S. adults over the age of 20 years have *high blood pressure or hypertension* (defined as a systolic blood pressure ≥ 130 mm Hg or a diastolic blood pressure ≥ 80 mm Hg), representing an estimated 103 million people.⁶⁸ More than two-thirds of the U.S. adult population ≥ 60 years have hypertension. Projections show that by 2035, the total direct costs of hypertension could increase to an estimated \$220 billion.

- *Primary (essential) hypertension* is the most common cause of hypertension: risk factors include age, genetics, black race, obesity and weight gain, excessive salt intake, physical inactivity, and excessive alcohol use.

See Screening for Hypertension, pp. 236–237 in Chapter 8, General Survey, Vital Signs, and Pain, pp. 174–176 in Chapter 6, Health Maintenance and Screening, for discussion of the benefits of restricting dietary sodium and increasing physical activity for CVD risk reduction and control of hypertension.

- *Secondary hypertension* accounts for less than 5% of hypertension cases. Causes include obstructive sleep apnea, chronic kidney disease, renal artery stenosis, medications, thyroid disease, parathyroid disease, Cushing syndrome, hyperaldosteronism, pheochromocytoma, and coarctation of the aorta.

More than 30% of U.S. cardiovascular mortality and 16% of overall mortality is attributed to hypertension, representing an estimated 427,631 deaths in 2015.⁶⁸ In 2017, the American College of Cardiology (ACC) and AHA issued a guideline for “the prevention, detection, evaluation, and management of high blood pressure in adults.”⁷⁶ For patients with existing CVD, the guideline recommended using a treatment threshold and target blood pressure goal of 130/80 mm Hg; a treatment threshold of 140/90 mm Hg was suggested for patients who have had a stroke or transient ischemic attack.

Diabetes. Diabetes wreaks devastating health consequences worldwide—an estimated 422 million people had diabetes in 2014, and the number is expected to increase to over 600 million by 2040.⁶⁸ The dramatic increase in

obesity coupled with physical inactivity has created an epidemic of diabetes. In 2014, diabetes was estimated to affect over 12% of U.S. adults, or nearly 31 million people. This figure includes over 7 million adults who are undiagnosed. Another 82 million adults (34% of the population) have prediabetes. There are striking disparities in the age-adjusted diabetes prevalence among adults: ~7% to 12% of whites and Asian Americans compared to ~13% to 14% of Hispanics and blacks. Unfortunately, only 21% of those affected are treated and controlled, and diabetes is associated with a nearly twofold increased risk of CVD events and mortality.

Although diabetes unequivocally increases the risk of CVD, early detection and intensive glycemic control has not been firmly established to improve cardiovascular outcomes. Dyslipidemia has been hypothesized to play a significant role in the accelerated atherosclerosis found in patients with diabetes. The fact that treatment of hyperlipidemia has consistently been shown to reduce CVD events in patients with diabetes supports this view. Guidelines recommend treating adults with diabetes with at least a moderate dose of statin therapy ([Fig. 16-33](#)).⁶⁹

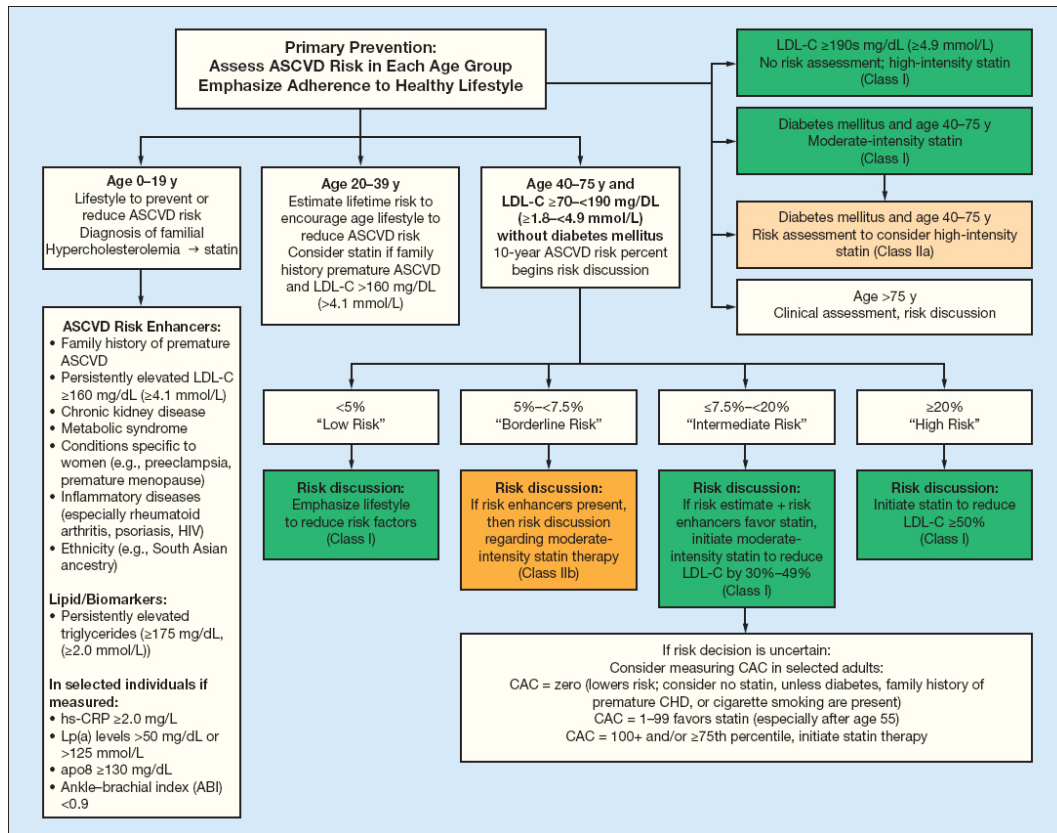

FIGURE 16-33. American College of Cardiology/American Heart Association cholesterol guideline, 2018. ASCVD, atherosclerotic cardiovascular disease; CAC, coronary artery calcium; CHD, coronary heart disease; HIV, human immunodeficiency syndrome; hs-CRP, high-sensitivity C-reactive protein; LDL-C, low-density lipoprotein cholesterol. (Reprinted with permission from Grundy SM et al. *Circulation*. 2018;139(25):e1082-e1143. Copyright © 2018 American Heart Association, Inc.)

Dyslipidemias. The U.S. Preventive Services Task Force (USPSTF) has issued a grade B recommendation for initiating low-to-moderate dose statins for primary CVD prevention in adults aged 40 to 75 years who have one or more CVD risk factors (dyslipidemia, diabetes, hypertension, or smoking) and a 10-year calculated CVD event risk $\geq 10\%$.⁸⁸ Implementing this recommendation means periodically (every 5 years is considered a reasonable interval) measuring lipid levels in all adults aged 40 to 75 years without existing CVD.

In 2018, the ACC/AHA published “a guideline on the treatment of blood cholesterol to reduce atherosclerotic cardiovascular risk in adults.”⁶⁹ This guideline, summarized in Figure 16-33, offers evidence-based recommendations for initiating statin therapy based on risk level as estimated

by CVD risk calculator (see [Box 16-21](#)). The guideline notes that high-intensity therapy lowers low-density lipoprotein (LDL) cholesterol by about 50% and moderate-intensity therapy lowers LDL cholesterol by 30% to 50%. The guideline also states that clinicians and patients should engage in shared decision making, addressing the potential benefits and harms of prescribing statins and eliciting patient preferences before initiating therapy. The guideline firmly emphasizes the importance of encouraging all patients to adhere to a healthy lifestyle.

Metabolic Syndrome. *Metabolic syndrome* consists of a cluster of risk factors that increase risk of both CVD and diabetes. The prevalence of this syndrome in U.S. adults ≥ 20 years of age is approximately 34% among women and 29% among men.⁶⁸ Metabolic syndrome is diagnosed when any three of the following five risk factors are present (1) an elevated waist circumference (population- and country-specific), (2) elevated triglycerides, (3) reduced HDL cholesterol, (4) elevated blood pressure, and (5) elevated fasting plasma glucose. When a patient presents with comorbid conditions, the risk for future CVD is greater than with any one factor presenting alone. Metabolic syndrome should be considered largely a “disease of unhealthy lifestyle.”

Other Risk Factors: Smoking, Family History, and Obesity. Risk factors such as smoking, family history, and obesity contribute substantially to the population burden of CVD.⁶⁸ *Smoking* increases a person’s risk of CHD and stroke by two- to fourfold compared to nonsmokers or past smokers who quit >10 years previously. About a third of the annual coronary heart disease deaths in the population, or over 120,000 deaths, are attributed to smoking.⁹¹ Among adults, 12% report a *family history* of heart attack or angina before age 50 years. Along with a family history of premature revascularization, this risk factor is associated with about a 50% increased lifetime risk for CHD and for CVD mortality. *Obesity*, or BMI over 30 kg/m², is significantly associated with increased overall mortality and death from CVD.^{92,93}

See Screening for Hypertension, pp. 236–237 in [Chapter 8](#), General Survey, Vital Signs, and Pain, pp. 178–179 in [Chapter 6](#), Health Maintenance and Screening regarding smoking cessation and weight reduction.

Promoting Lifestyle Change and Risk Factor Modification

Motivating behavior change is challenging, but it is an essential clinical skill for risk factor reduction. Promoting cardiovascular health is a high priority for *Healthy People 2020*, an initiative from the U.S. Department of Health and Human Services’ Office of Disease Prevention and Health Promotion. Objectives include increases in physical activity and reductions in: the prevalence of hypertension, tobacco use, and obesity; consumption of calories from solid fats and added sugars; and CHD deaths.⁹⁴ The well-known *Prochaska model* is a useful tool for assessing patient “readiness to change” and tailoring advice to the patient’s level of motivation.⁹⁵

The USPSTF has given a grade B recommendation for referring adults who are overweight or obese and have additional cardiovascular risk factors to intensive behavioral counseling interventions that encourage a healthy diet and physical activity.⁹⁶ The ACC/AHA recommendations on lifestyle management address diet, physical activity, body weight, and tobacco avoidance, as well as controlling hypertension and diabetes.⁸⁴

See Lifestyle Modification and Blood Pressure, pp. 215–228 in Chapter 8, General Survey, Vital Signs, and Pain, pp. 172–175 in Chapter 6, Health Maintenance and Screening for counseling regarding optimal weight, nutrition and diet, physical activity, and tobacco cessation.

Table 16-1. Selected Heart Rates and Rhythms
Cardiac rhythms may be classified as regular or irregular. When rhythms are irregular, or rates are either fast or slow, obtain an ECG to identify the origin of the beats (sinus node, AV node, atrium, or ventricle) and the conduction pattern. The normal range for normal sinus rhythm is reported at 60 to 100 beats/min. Note that AV nodal rhythms, including AV block, may have a fast, normal, or slow ventricular rate.

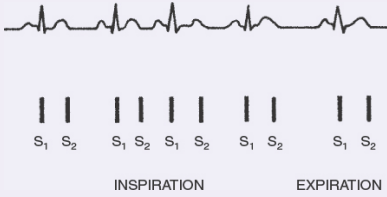
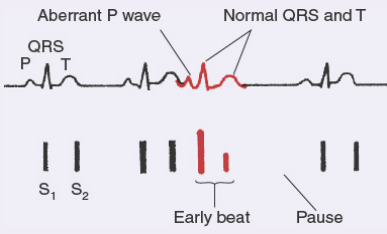
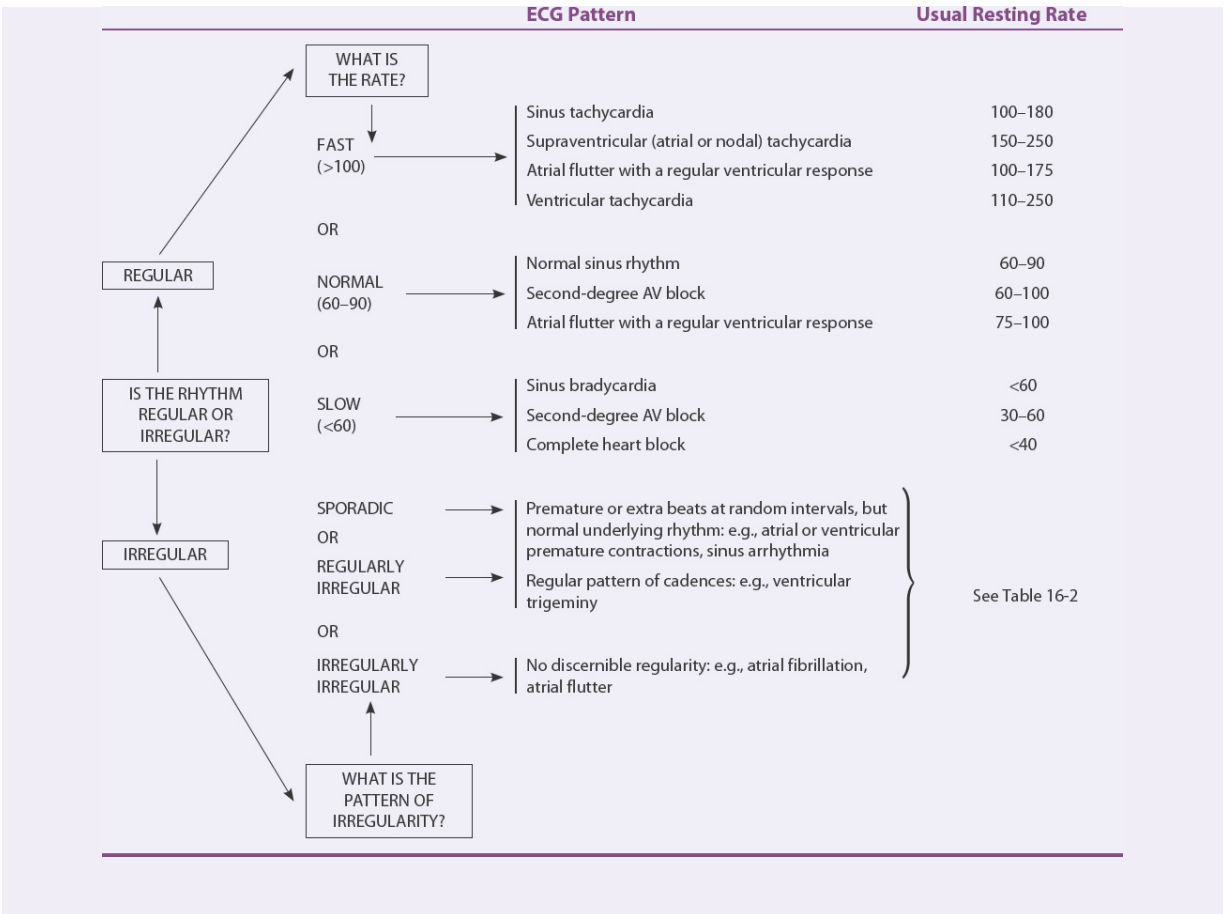

Table 16-2. Selected Irregular Rhythms

Type of Rhythm	ECG Waves and Heart Sounds	
SPORADIC Sinus Arrhythmia	 <p>INSPIRATION EXPIRATION</p>	<p>Rhythm. The heart varies cyclically, usually speeding up with inspiration and slowing down with expiration.</p> <p>Heart Sounds. Normal, although S₁ may vary with the heart rate.</p>
Atrial or Nodal Premature Contractions (Supraventricular)	 <p>Aberrant P wave Normal QRS and T</p> <p>QRS P T</p> <p>S₁ S₂ Early beat Pause</p>	<p>Rhythm. A beat of atrial or nodal origin comes earlier than the next expected normal beat. A pause follows, and then the rhythm resumes.</p> <p>Heart Sounds. S₁ may differ in intensity from the S₁ of normal beats, and S₂ may be decreased.</p>

**SPORADIC
Ventricular
Premature
Contractions**
(*Ventricular
bigeminy or
trigeminy*)



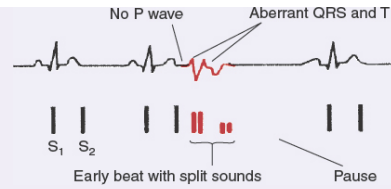

Rhythm. A beat of ventricular origin comes earlier than the next expected normal beat. A pause follows, and the rhythm resumes.

Heart Sounds. S_1 may differ in intensity from the S_1 of the normal beats, and S_2 may be decreased. Both sounds are likely to be split.

**IRREGULARLY
IRREGULAR
Atrial Fibrillation
and Atrial Flutter
with Varying AV
Block**



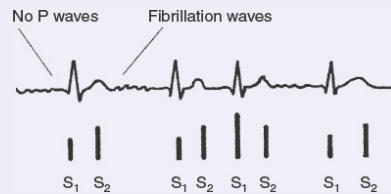

Rhythm. The ventricular rhythm is totally irregular, although short runs of the irregular ventricular rhythm may seem regular.

Heart Sounds. S_1 varies in intensity.

Table 16-3. Syncope and Similar Disorders

	Mechanism	Precipitating Factors	Predisposing Factors	Prodromal Manifestations	Postural Associations	Recovery
Vasovagal Syncope (Common Faint) and Vasodepressor Syncope	For vasovagal syncope: reflex withdrawal of sympathetic tone and increased vagal tone causing drop in blood pressure and heart rate For vasodepressor syncope: same mechanism but no vagal surge or drop in heart rate Baroreflexes normal	Strong emotion such as fear or pain, prolonged standing, hot humid environment	Fatigue, hunger, preload reduction from dehydration, diuretics, vasodilators	Usually >10 s; palpitations, nausea, blurred vision, warmth, pallor, diaphoresis, lightheadedness	Usually occurs when standing, at times when sitting	Prompt return of consciousness after lying down, but pallor, weakness, nausea, and slight confusion may persist for a time; most common type of syncope
Orthostatic Hypotension (drop in systolic blood pressure of ≥ 20 mm Hg or in diastolic blood pressure of ≥ 10 mm Hg within 3 min of standing) ⁹⁵⁻¹⁰⁰	Gravitationally mediated redistribution and pooling of 300–800 mL blood in the lower extremities and splanchnic venous system, caused by decreased venous return and an excessive fall in cardiac output, or by an inadequate vasoconstrictor mechanism (with inadequate release of norepinephrine) Hypovolemia, a diminished blood volume insufficient to maintain cardiac output and blood pressure	Standing up Standing up after hemorrhage or dehydration	Aging; antihypertensive vasodilator drugs; prolonged bed rest central disorders: Parkinson disease, multiple system atrophy; dementia with Lewy bodies; peripheral neuropathy; diabetes, amyloidosis Bleeding from the GI tract or trauma, potent diuretics, vomiting, diarrhea, polyuria	Lightheadedness, dizziness, cognitive slowing, fatigue; often none Lightheadedness and palpitations (tachycardia) on standing up	Occurs soon after standing Supine hypertension is common Occurs soon after standing up	Prompt return to normal when lying down Improves with volume repletion
Cough Syncope	Neurally mediated, possibly from reflex vasodepressor-bradycardia response; cerebral hypoperfusion, increased CSF pressure also proposed	Severe paroxysm of coughing	COPD, asthma, pulmonary hypertension; typically occurs in overweight middle-aged patients	Often none except for cough; blurred vision, lightheadedness may occur	May occur in any position	Prompt return to normal after a few seconds
Micturition Syncope	Vasovagal response, sudden hypotension proposed	Emptying the bladder after getting out of bed to void	Nocturia, usually in elderly or adult men	Often none	Commonly just after (or during) voiding after standing up	Prompt return to normal
Cardiovascular Disorders^{96,101}						
<i>Arrhythmias</i>	Decreased cardiac output from cardiac ischemia, ventricular arrhythmias, prolonged QT syndrome, persistent bradycardia, infra fascicular block causing cerebral hypoperfusion; often sudden onset, sudden offset	Sudden change in rhythm to bradycardia or tachyarrhythmia	Ischemic or valvular heart disease, conduction abnormalities, pericardial disease, cardiomyopathy; aging decreases tolerance of abnormal rhythms	Palpitations, usually lasting <5 s; often none	May occur in any position	Prompt return to normal when arrhythmia resolves; most common cause of cardiac syncope; cardiogenic syncope has a 6-mo mortality >10%
<i>Aortic Stenosis and Hypertrophic Cardiomyopathy</i>	Vascular resistance falls with exercise, but cardiac output does not rise due to outflow obstruction	Exercise	Cardiac disorders	Chest pain, often none; onset is sudden	Occurs with or after exercise	Usually a prompt return to normal
<i>Myocardial Infarction</i>	Sudden arrhythmia or decreased cardiac output	Variable, often exertion	Coronary artery disease, coronary ischemia or vasospasm	Ischemic chest pain; may be silent	May occur in any position	Variable; related to time to diagnosis and treatment
<i>Massive Pulmonary Embolism</i>	Sudden hypoxia or decreased cardiac output	Variable, including prolonged bed rest, major surgery, clotting disorders, pregnancy	Deep vein thrombosis, bed rest, hypercoagulable states (systemic lupus erythematosus, cancer), protein S or C deficiency, antithrombin III deficiency, estrogen therapy	Tachypnea, chest or pleuritic pain, dyspnea, anxiety, cough	May occur in any position	Related to time to diagnosis and treatment
Disorders Resembling Syncope <i>Hypocapnia due to Hyperventilation</i>	Constriction of cerebral blood vessels from hypocapnia induced by hyperventilation	Anxiety, panic disorder	Anxiety	Dyspnea, palpitations, chest discomfort, numbness, and tingling in hands and around the mouth lasting several minutes; consciousness is often maintained	May occur in any position	Slow improvement as hyperventilation ceases
<i>Hypoglycemia</i>	Insufficient glucose to maintain cerebral metabolism; epinephrine release contributes to symptoms; true syncope is uncommon	Variable, including fasting	Insulin therapy and a variety of metabolic disorders	Sweating, tremors, palpitations, hunger, headache, confusion, abnormal behavior, coma	May occur in any position	Variable, depending on severity and treatment
<i>Fainting from Conversion Disorder (Termed "Functional Neurologic Symptom Disorder" in DSM-5)</i>	Unknown mechanism Skin color, vital signs may be normal; sometimes with bizarre purposeful movements; usually occurs when other people present	Stress or trauma, psychological or physical Sometimes no precipitant identified	History of multiple somatic symptoms Often dissociative symptoms such as depersonalization, derealization, dissociative amnesia, or maladaptive personality traits associated with past child abuse or neglect	Variable	A slump to the floor, often from a standing position, without injury	Variable; may be prolonged, often with fluctuating responsiveness and inconsistent neurologic findings

Table 16-4. Abnormalities of the Arterial Pulse and Pressure Waves

Normal



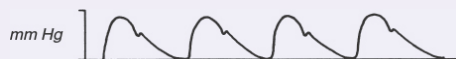

The pulse pressure is approximately 30–40 mm Hg. The pulse contour is smooth and rounded. (The notch on the descending slope of the pulse wave is not palpable.)

Small Weak Pulses



The pulse pressure is diminished, and the pulse feels weak and small. The upstroke may feel slowed, the peak prolonged. Causes include (1) decreased stroke volume, as in heart failure, hypovolemia, and severe aortic stenosis; and (2) increased peripheral resistance, as in exposure to cold and severe heart failure.

Large Bounding Pulses



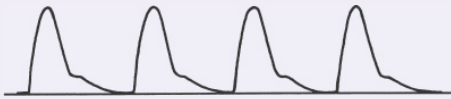

The pulse pressure is increased, and the pulse feels strong and bounding. The rise and fall may feel rapid, the peak brief. Causes include (1) increased stroke volume, decreased peripheral resistance, or both, as in fever, anemia, hyperthyroidism, aortic regurgitation, arteriovenous fistulas, and patent ductus arteriosus; (2) increased stroke volume because of slow heart rates, as in bradycardia and complete heart block; and (3) decreased compliance (increased stiffness) of the aortic walls, as in aging or atherosclerosis.

Bisferiens Pulse



A bisferiens pulse is an increased arterial pulse with a double systolic peak, detected during moderate compression of the artery. Causes include pure aortic regurgitation, combined aortic stenosis and regurgitation, and hypertrophic cardiomyopathy.

Pulsus Alternans



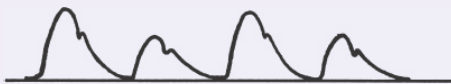

The pulse is completely regular but has alternating strong and weak beats. If there is only a slight difference between the strong and weak beats, detection requires use of a blood pressure cuff (see p. 512). Pulsus alternans indicates severe left ventricular failure.

Bigeminal Pulse



This disorder may mimic pulsus alternans. A bigeminal pulse is caused by a normal beat alternating with a premature contraction. The stroke volume of the premature beat is diminished in relation to that of the normal beats, and the pulse varies in amplitude accordingly.

Paradoxical Pulse



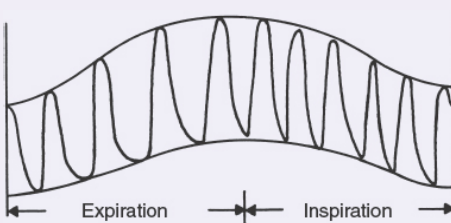

A paradoxical pulse may be detected by a palpable decrease in the pulse amplitude on quiet inspiration. If the sign is less pronounced, a blood pressure cuff is needed. Systolic pressure decreases by >10–12 mm Hg during inspiration. A paradoxical pulse occurs in pericardial tamponade, exacerbations of asthma and COPD, and constrictive pericarditis.

Table 16-5. Variations and Abnormalities of the Ventricular Impulses

In the healthy heart, the *left ventricular impulse* is usually the PMI. This brief impulse is generated by the movement of the ventricular apex against the chest wall during contraction. The *right ventricular impulse* is normally not palpable beyond infancy, and its

characteristics are indeterminate. Learn the classical descriptors of the normal left ventricular PMI:

- **Location:** in the fourth or fifth left intercostal space, at the midclavicular line
- **Diameter:** discrete, or ≤ 2 cm
- **Amplitude:** *brisk* and *tapping*
- **Duration:** $\leq 2/3$ of systole

Careful examination of the ventricular impulse gives you important clues about underlying cardiovascular hemodynamics. The characteristics of the ventricular impulse change as the left and right ventricles adapt to high-output states (anxiety, hyperthyroidism, and severe anemia) and to the more pathologic conditions of chronic pressure or volume overload. In addition to the normal *brisk tapping* PMI, learn to recognize three additional types of ventricular impulses and their distinguishing features in the table below:

- **Hyperkinetic:** The *hyperkinetic ventricular impulse* from transiently increased stroke volume—this change does not necessarily indicate heart disease.
- **Sustained:** The *sustained* ventricular impulse of ventricular hypertrophy from chronic pressure load, known as increased afterload (see p. 519).
- **Diffuse:** The *diffuse* ventricular impulse of ventricular dilation from chronic volume overload, or *increased preload*.

	Left Ventricular Impulse			Right Ventricular Impulse		
	Hyperkinetic	Pressure Overload	Volume Overload	Hyperkinetic	Pressure Overload	Volume Overload
Examples of Causes	Anxiety, hyperthyroidism, severe anemia	Aortic stenosis, hypertension	Aortic or mitral regurgitation; cardiomyopathy	Anxiety, hyperthyroidism, severe anemia	Pulmonic stenosis, pulmonary hypertension	Atrial septal defect
Location	Normal	Normal	Displaced to the left and possibly downward	Third, fourth, or fifth left intercostal spaces	Third, fourth, or fifth left intercostal spaces, subxiphoid area	Left sternal border, extending toward the left cardiac border, subxiphoid area
Diameter	~ 2 cm, though increased amplitude may make diameter feel larger	> 2 cm	> 2 cm	Not useful	Not useful	Not useful
Amplitude	More forceful tapping	More forceful tapping	<i>Diffuse</i>	Slightly more forceful	More forceful	Slightly to markedly more forceful
Duration	$< 2/3$ systole	<i>Sustained</i> (up to S_2)	Often slightly sustained	Normal	<i>Sustained</i>	Normal to slightly sustained

Table 16-6. Variations in the First Heart Sound— S_1

Normal Variations

S_1 is softer than S_2 at the *base* (right and left second intercostal spaces).



	 <p>S₁ S₂</p>	
	 <p>S₁ S₂</p>	S ₁ is often but not always louder than S ₂ at the apex.
Accentuated S₁	 <p>S₁ S₂</p>	S ₁ is accentuated in (1) tachycardia, rhythms with a short PR interval, and high cardiac output states (e.g., exercise, anemia, hyperthyroidism) and (2) mitral stenosis.
Diminished S₁	 <p>S₁ S₂</p>	S ₁ is diminished in first-degree heart block, left bundle branch block, and myocardial infarction. Early mitral valve closure occurring before ventricular contraction also causes a soft S ₁ , seen in severe aortic regurgitation.
Varying S₁	 <p>S₁ S₂ S₁</p>	S ₁ varies in intensity (1) in complete heart block, when atria and ventricles are beating independently of each other and (2) in any totally irregular rhythm (e.g., atrial fibrillation). In these situations, the mitral valve is in varying positions before being shut by ventricular contraction. Its closure sound, therefore, varies in loudness.
Split S₁	 <p>S₁ S₁</p>	Delayed closure of the tricuspid valve increases splitting of S ₁ , best heard along the lower left sternal border where the tricuspid component, often too faint to be heard, becomes audible. A more prominent split S ₁ than normal occurs in right bundle branch block. This split may rarely be heard at the apex, but must be distinguished from an S ₄ , an aortic ejection sound, and an early systolic click.

Table 16-7. Variations in the Second Heart Sound—S₂

Inspiration Expiration

Physiologic Splitting



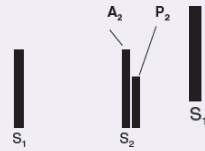

Listen for *splitting* of S_2 in the *second or third left intercostal space*. The pulmonic component of S_2 is usually too faint to be heard at the apex or aortic area, where S_2 is a single sound derived only from aortic valve closure. Normal splitting is *accentuated by inspiration*, which increases the interval between A_2 and P_2 , and *disappears on expiration*.

Pathologic Splitting (Audible splitting occurs during expiration and suggests heart disease.)



Wide physiologic splitting of S_2 refers to an increase in the usual splitting of S_2 during inspiration that persists throughout the respiratory cycle. Wide splitting is caused by delayed closure of the pulmonic valve (as in pulmonic stenosis or right bundle branch block) or early closure of the aortic valve (mitral regurgitation). Right bundle branch block is illustrated here.



Fixed splitting refers to wide splitting that does not vary with respiration, often due to prolonged right ventricular systole, seen in atrial septal defect.



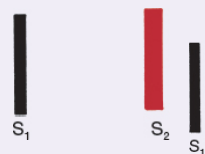

Paradoxical or reversed splitting refers to splitting that appears on expiration and disappears on inspiration. Closure of the aortic valve is abnormally delayed so that A_2 follows P_2 in expiration. Normal inspiratory delay of P_2 makes the split disappear. The most common cause is left bundle branch block.

A_2 and P_2 : Second Right Intercostal Space

A_2 with Increased Intensity (A_2 can usually be heard only in right second intercostal space): occurs in systemic hypertension because of the increased pressure load. Increased intensity also occurs when the aortic root is dilated, attributed to the increased proximity of the aortic valve to the chest wall.

P_2 with Increased Intensity: When P_2 is equal to or louder than A_2 , suspect pulmonary hypertension. Other causes include a dilated pulmonary artery and an atrial septal defect. When a split S_2 is heard

A_2 Decreased or Absent: occurs in calcific aortic stenosis due to valve immobility. If A_2 is inaudible, no splitting is heard.

P_2 Decreased or Absent: This usually occurs from the increased AP diameter of the chest associated with aging. It can also result from pulmonic stenosis. If P_2 is inaudible, no splitting is heard.

widely, extending to the apex and the right base, P_2 is accentuated.

Table 16-8. Extra Heart Sounds in Systole

There are two kinds of extra heart sounds in systole: (1) early ejection sounds and (2) clicks, commonly heard in mid- and late systole.

Early Systolic Ejection Sounds



Early systolic ejection sounds occur shortly after S_1 , coincident with sudden pathologic halting of the aortic and pulmonic valves as they open in early systole.¹⁰² They are relatively high in pitch, have a sharp clicking quality, and are best heard with the diaphragm. An ejection sound indicates CVD.

Listen for an *aortic ejection sound* at both the base and apex. It may be louder at the apex and usually does not vary with respiration. An aortic ejection sound may accompany a dilated aorta, or aortic valve disease from congenital stenosis or a bicuspid aortic valve.^{103,104}

A *pulmonic ejection sound* is heard best in the second and third left intercostal spaces. When S_1 , usually relatively soft in this area, appears to be loud, consider a possible pulmonic ejection sound. Its intensity often *decreases with inspiration*. Causes include dilatation of the pulmonary artery, pulmonary hypertension, and pulmonic stenosis.

Systolic Clicks

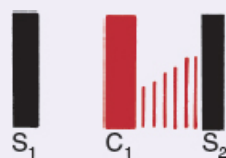

Systolic clicks are usually caused by *mitral valve prolapse*—an abnormal systolic ballooning of part of the mitral valve into the left atrium related to leaflet redundancy and elongation of the chordae tendineae. The clicks are usually mid- or late systolic. Prolapse of the mitral valve is a common cardiac condition, affecting about 2–3% of the general population, with equal prevalence in men and women.^{105–107} Systolic clicks may also be of extracardiac or mediastinal origin.



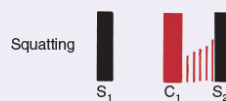

The click is usually single, but there may be more than one, usually at or medial to the apex, but also at the lower left sternal border. The click is high pitched, so best heard with the diaphragm. It is often followed by a late systolic murmur from mitral regurgitation that crescendos up to S_2 . Auscultatory findings are

notably variable. Most patients have only a click, some have only a murmur, and some have both.



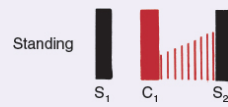

In *mitral valve prolapse*, findings vary from one examination to the next and often change with body position. Several positions are recommended to identify the syndrome: supine, seated, squatting, and standing. *Squatting (and the Valsalva release phase) delays the click and murmur due to increased venous return; standing (and the Valsalva strain phase) moves them closer to S₁* (see p. 528).

Table 16-9. Extra Heart Sounds in Diastole

Opening Snap



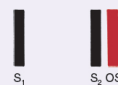

The opening snap (OS) is a very early diastolic sound caused by abrupt deceleration during the opening of a *stenotic mitral valve*. It is best heard just medial to the apex and along the lower left sternal border. If loud, an OS radiates to the apex and to the pulmonic area, where it may be mistaken for the pulmonic component of a split S₂. Its high pitch and snapping quality help to distinguish it from an S₂, but it becomes less audible as the valve leaflets become more calcified. It is heard better with the *diaphragm*.

S₃



You will detect *physiologic S₃* frequently in children and young adults to the age of 35 or 40 years, and often during the last trimester of pregnancy. Occurring early in diastole during rapid ventricular filling, it is later than an OS, dull and low in pitch, and heard best at the apex in the left lateral decubitus position. The bell of the stethoscope should be used with very light pressure.

A *pathologic S₃* or *ventricular gallop* sounds like a physiologic S₃. An S₃ in adults over age 40 years is usually pathologic, arising from high left ventricular filling pressures and abrupt deceleration of inflow across the mitral valve at the end of the rapid filling phase of diastole.^{108,109} Causes include decreased myocardial contractility, heart failure, and ventricular volume overload from aortic or mitral regurgitation, and left-to-right shunts.

Listen for a *left-sided S₃* at the apex in the left lateral decubitus position. A *right-sided S₃* is usually heard along the lower left sternal border or below the

xiphoid with the patient supine and is louder on inspiration. The term *gallop* comes from the cadence of three heart sounds, especially at rapid heart rates, which sounds like “Kentucky.”

S₄



An S₄ (*atrial sound* or *atrial gallop*) occurs just before S₁. It is dull, low in pitch, and best heard at the apex with the bell. Listen at the lower left sternal border for a right ventricular S₄ (or in the subxiphoid area if obstructive lung disease). An S₄ is occasionally normal, especially in trained athletes and older age groups. More commonly, it is due to ventricular hypertrophy or fibrosis causing stiffness and increased resistance (or decreased compliance) during ventricular filling following atrial contraction.^{2,110}

Causes of a left-sided S₄ include hypertensive heart disease, aortic stenosis, and ischemic and hypertrophic cardiomyopathy.

A *left-sided* S₄ is heard best at the apex in the left lateral decubitus position, with a cadence like “Tennessee.” The less common *right-sided* S₄ is heard along the lower left sternal border or below the xiphoid. It often gets louder with inspiration. Causes include pulmonary hypertension and pulmonic stenosis.

An S₄ is also associated with delayed conduction between the atria and ventricles. This delay separates the normally faint atrial sound from the louder S₁ and makes it audible. An S₄ is never heard when there are no atrial contractions (absent during atrial fibrillation).

Occasionally, a patient has both an S₃ and an S₄, producing a *quadruple rhythm* of four heart sounds. At rapid heart rates, the S₃ and S₄ may merge into one loud extra heart sound, called a *summation gallop*.

Table 16-10. Midsystolic Murmurs

Midsystolic ejection murmurs are the most common kind of heart murmur. They may be (1) *innocent*—without any detectable physiologic or structural abnormality; (2) *physiologic*—from physiologic changes in body metabolism; or (3) *pathologic*—arising from structural

abnormalities in the heart or great vessels.^{61,63,64} Midsystolic murmurs tend to peak near midsystole and usually stop before S_2 . The crescendo–decrescendo or “diamond” shape is not always audible. The gap between the murmur and S_2 helps to distinguish midsystolic from pansystolic murmurs.







	Innocent Murmur	Physiologic Murmurs	Pathologic Murmurs		
			Aortic Stenosis ^{106,111,112}	Hypertrophic Cardiomyopathy ¹¹³	Pulmonic Stenosis ¹¹⁴
Murmur					
Location	Left second to fourth intercostal spaces between the left sternal border and the apex	Similar to innocent murmurs	Right second and third intercostal spaces	Left third and fourth intercostal spaces	Left second and third intercostal spaces
Radiation	Minimal		Often to the carotids, down the left sternal border, even to the apex. If severe, may radiate to left second and third intercostal spaces	Down the left sternal border to the apex, possibly to the base, but not to the neck	If loud, toward the left shoulder and neck
Intensity	Grades 1 to 2, possibly 3		Sometimes soft, but often loud, with a thrill	Variable. See Maneuvers.	Soft to loud; if loud, associated with a thrill
Pitch	Soft to medium		Medium, harsh; crescendo–decrescendo may be higher at the apex	Medium	Medium; crescendo–decrescendo
Quality	Variable		Often harsh; may be more musical at the apex	Harsh	Often harsh
Maneuvers	Usually decreases or disappears on sitting		Heard best with the patient sitting and leaning forward	Intensity decreases with squatting and Valsalva release phase (increases venous return), increases with standing and Valsalva strain phase (decreases left ventricular volume) (see p. 528)	
Associated Findings	None: normal splitting, no ejection sounds, no diastolic murmurs, and no palpable evidence of ventricular enlargement. Occasionally, both an innocent murmur and pathologic murmur are present.	Signs of physiologic causes (see mechanisms below)	As aortic stenosis worsens, the murmur peaks later in systole, and A_2 decreases in intensity. A_2 may be delayed and merged with P_2 → single S_2 on expiration or a paradoxical S_2 split. Carotid upstroke may be delayed, with a slow rise, small amplitude, and decreased volume. The hypertrophied left ventricle may produce a sustained apical impulse and an S_4 due to decreased compliance. After age 40 years there may be a dilated aorta and murmur of aortic regurgitation. Subendocardial ischemia due to poor coronary perfusion distal to the valve causes angina and syncope.	The carotid upstroke rises quickly, unlike aortic stenosis. The apical impulse is sustained. S_2 may be single. An S_4 is usually present at the apex (unlike mitral regurgitation). Usually benign, but progresses in 25% to syncope, ischemia, atrial fibrillation, dilated cardiomyopathy and heart failure, and stroke, with increased risk of sudden death.	The JVP is usually normal but may have prominent a wave. The right ventricular impulse is often sustained. An early pulmonic ejection sound is present in mild to moderate stenosis. In severe stenosis, S_2 is widely split and P_2 softens. May hear a right-sided S_2 over the left sternal border.
Mechanism	Turbulent blood flow, probably generated by ventricular ejection of blood into the aorta from the left and occasionally the right ventricle. Very common in children and young adults but may also be present in older adults. There is no underlying CVD.	Turbulence due to a temporary increase in blood flow in predisposing conditions such as anemia, pregnancy, fever, and hyperthyroidism.	Significant stenosis causes turbulent blood flow across the valve and increases left ventricular afterload. The most common cause is valve calcification in older adults, at times progressing from nonobstructing sclerosis (present in 25%) to stenosis. The second most common cause is a congenital bicuspid aortic valve, often not recognized until adulthood.	Unexplained diffuse or focal ventricular hypertrophy with myocyte disarray and fibrosis associated with unusually rigid ejection of blood from the left ventricle during systole. Outflow tract obstruction of flow may coexist. Associated distortion of the mitral valve may cause mitral regurgitation.	Primarily a congenital disorder with valvular, supravulvar, or subvalvular stenosis. Stenosis impairs flow across the valve, increasing right ventricular afterload. In an atrial septal defect, increased flow across the pulmonic valve may mimic pulmonic stenosis.

Table 16-11. Pansystolic (Holosystolic) Murmurs

Pansystolic (holosystolic) murmurs are pathologic, arising from blood flow from a chamber with high pressure to one of lower pressure, through a valve or other structure that should be closed. The murmur begins immediately with S_1 and continues up to S_2 .

	Mitral Regurgitation ^{106,115–117}	Tricuspid Regurgitation ^{118–120}	Ventricular Septal Defect
Murmur			
Location	Apex	Lower left sternal border. If right ventricular pressure is high and the ventricle is enlarged, the murmur may be loudest at the apex and confused with mitral regurgitation.	Left third, fourth, and fifth intercostal spaces

	<p><i>Radiation.</i> To the left axilla, less often to the left sternal border</p> <p><i>Intensity.</i> Soft to loud; if loud, associated with an apical thrill</p> <p><i>Pitch.</i> Medium to high</p> <p><i>Quality.</i> Blowing, holosystolic</p> <p><i>Maneuvers.</i> Unlike tricuspid regurgitation, the intensity of the murmur does not change with inspiration.</p>	<p><i>Radiation.</i> To the right of the sternum, to the xiphoid area, and at times to the left midclavicular line, but not into the axilla.</p> <p><i>Intensity.</i> Variable</p> <p><i>Pitch.</i> Medium</p> <p><i>Quality.</i> Blowing, holosystolic</p> <p><i>Maneuvers.</i> Unlike mitral regurgitation, the intensity increases with inspiration.</p>	<p><i>Radiation.</i> Often wide, depending on the size of the defect.</p> <p><i>Intensity.</i> Often very loud, with a thrill. Smaller defects have louder murmurs.</p> <p><i>Pitch.</i> High, holosystolic. Smaller defects have murmurs with a higher pitch.</p> <p><i>Quality.</i> Often harsh</p>
Associated Findings	<p>S₁ normal (75%), loud (12%), soft (12%)</p> <p>An apical S₃ reflects volume overload of the left ventricle.</p> <p>The apical impulse may be <i>diffuse</i> and laterally displaced. There may be a sustained lower left parasternal impulse from a dilated left atrium.</p>	<p>The right ventricular impulse is increased in amplitude and may be sustained.</p> <p>The JVP is often elevated in severe tricuspid regurgitation, with large v waves in the jugular veins, a pulsatile liver, ascites, and edema.</p>	<p>S₂ may be obscured by the loud murmur.</p> <p>Findings and associated findings vary with the size of the defect. Larger defects cause left-to-right shunts, pulmonary hypertension, and right ventricular overload.</p>
Mechanism	<p>When the <i>mitral valve fails to close fully in systole</i>, blood regurgitates from left ventricle to left atrium, causing the murmur and increasing left ventricular preload, ultimately leading to left ventricular dilatation. Causes are structural, from mitral valve prolapse, infectious</p>	<p>When the <i>tricuspid valve fails to close fully in systole</i>, blood regurgitates from RV to right atrium, producing a murmur. The most common causes are: right ventricular failure and dilatation, with resulting enlargement of the tricuspid orifice, often induced by pulmonary</p>	<p>A ventricular septal defect is a congenital abnormality classified according to one of four locations in the ventricular septum. The defect is a conduit for <i>blood flow from the relatively high-pressure left</i></p>

endocarditis, rheumatic heart disease, and collagen vascular disease; and functional, from ventricular dilatation and dilatation of the mitral valve annulus and from leaflet, papillary muscle, or chordae tendineae dysfunction.

hypertension or left ventricular failure; and endocarditis—the RV and pulmonary artery pressures are low, so the murmur is early systolic.

ventricle into the low-pressure right ventricle. The defect may be accompanied by aortic regurgitation, tricuspid regurgitation, and aneurysms of the ventricular septum; an uncomplicated lesion is described here.

Table 16-12. Diastolic Murmurs

Diastolic murmurs are always pathologic. There are two basic types in adults. Early decrescendo diastolic murmurs signify regurgitant flow through an incompetent semilunar valve, usually the aortic. Rumbling diastolic murmurs in mid- or late diastole point to stenosis of an AV valve, usually the mitral. Diastolic murmurs are less common than systolic murmurs and more difficult to hear, requiring more meticulous examination.

Aortic Regurgitation^{121–124}

Mitral Stenosis^{120,122}



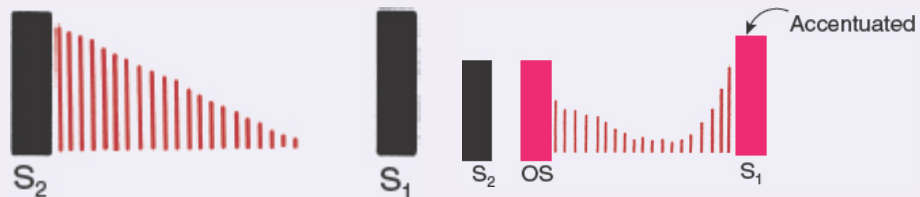

Murmur

Location. Left second to fourth intercostal spaces

Radiation. If loud, to the apex, perhaps to the right sternal border

Intensity. Grades 1 to 4

Pitch. High. *Use the diaphragm.*

Quality. Blowing decrescendo; may be mistaken for breath sounds

Maneuvers. The murmur is heard best with the *patient sitting, leaning*

Location. Usually limited to the apex

Radiation. Little or none

Intensity. Grades 1 to 4

Pitch. Decrescendo low-pitched rumble with presystolic accentuation. *Use the bell.*

Maneuvers. Placing the bell exactly on the apical impulse,

forward, with breath held after exhalation.

turning the patient into a *left lateral position*, and mild exercise like handgrips make the murmur audible. It is heard better in exhalation.

Associated Findings

With advancing severity, the diastolic pressure drops to as low as 50 mm Hg; the pulse pressure can widen by >80 mm Hg.

The apical impulse becomes *diffuse*, displaced laterally and downward, and increased in diameter, amplitude, and duration. A systolic ejection sound may be present; S₂ is increased in aortic root dilatation and decreased if leaflets are thickened and calcified; and an S₃ often reflects ventricular dysfunction from both volume and pressure overload. A midsystolic flow murmur or a mitral diastolic (*Austin Flint*) murmur, usually with middiastolic and presystolic components, reflect increased regurgitant flow.

The arterial pulse wave collapses suddenly creating bounding arterial pulses with *pistol shot sounds* on light pressure of the diaphragm, especially with arm elevation (*Corrigan pulse*), a *to-fro murmur* over the brachial or femoral artery with firm pressure (*Duroziez sign*), and capillary pulsations with nail blanching (*Quincke pulses*).

S₁ is loud and may be palpable at the apex. An OS often follows S₂ and initiates the murmur.

If pulmonary hypertension develops, P₂ is accentuated, the right ventricular parasternal impulse becomes palpable, and the a wave of the JVP is more prominent. The apical impulse is small and tapping.

Atrial fibrillation occurs in about a third of symptomatic patients, with ensuing risks of thromboembolism.

Mechanism

The aortic valve leaflets fail to close completely during diastole, causing regurgitation from the aorta back into the left ventricle and left ventricular overload. The associated midsystolic flow murmur results from the ejection of this increased stroke volume across the aortic valve. The mitral diastolic (*Austin Flint*) murmur is seen in moderate to severe disease and attributed to diastolic impingement of the regurgitant

The stiffened mitral valve leaflets move into the left atrium in midsystole and narrow the valve opening, causing turbulence. The resulting murmur has two components: (1) middiastolic (during rapid ventricular filling) and (2) presystolic accentuation, possibly related to ventricular contraction. The most common cause worldwide is rheumatic fever, which causes fibrosis, calcification, and thickening of the

flow on the anterior leaflet of the mitral valve. Causes include leaflet abnormalities, aortic pathology (Marfan syndrome), and subvalvular abnormalities such as subaortic stenosis or an aortic septal defect.

leaflets and commissures, and chordal fusion.

Table 16-13. Cardiovascular Sounds with Both Systolic and Diastolic Components

Some cardiovascular sounds extend beyond one phase of the cardiac cycle. Three examples, all nonvalvular in origin, are: (1) a *venous hum*, a benign sound produced by turbulence of blood in the jugular veins—common in children; (2) a *pericardial friction rub*, produced by inflammation of the pericardial sac; and (3) *patent ductus arteriosus*, a congenital anomaly that persists after birth causing a left-to-right shunt from the aorta to the pulmonary artery. *Continuous murmurs* begin in systole and extend through S_2 into all or part of diastole, as in *patent ductus arteriosus*. Arteriovenous fistulas, common in patients on hemodialysis, also produce continuous murmurs.

Venous Hum



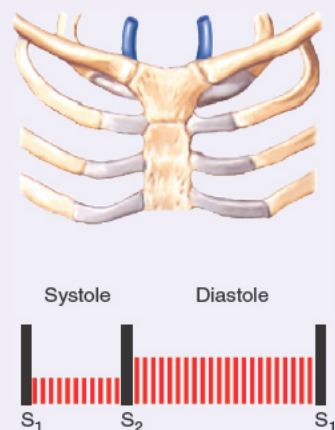

Pericardial Friction Rub^{56,125}



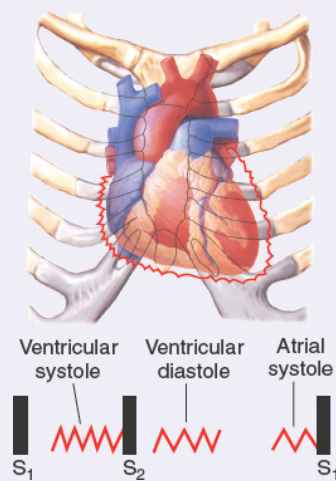

Patent Ductus Arteriosus



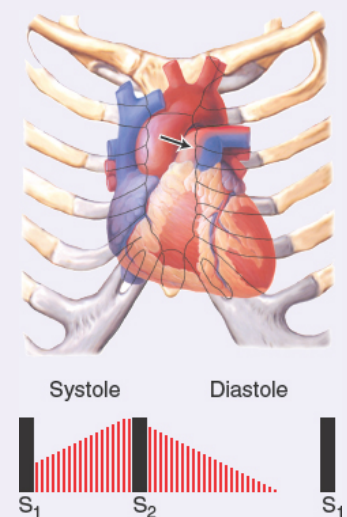

Timing

Continuous murmur without a silent interval. Loudest in diastole.

Inflammation of the visceral and parietal pericardium from pericarditis produces a coarse grating sound with one, two, or three components (ventricular

Continuous murmur in both systole and diastole, often with a silent interval late in diastole. Loudest in late systole, obscures S_2 , and fades in diastole.

		systole; ventricular filling and atrial contraction during diastole). Rubs are heard with and without pericardial effusions.	
Location	Above the medial third of the clavicles, especially on the right, often when the head is turned in the opposite direction. Best heard when patient in sitting position; disappears when patient supine.	Usually best heard in the left third intercostal space next to the sternum with the patient sitting and leaning forward with breath held after forced expiration. (In contrast, a pleural rub is heard only during inspiration.) May come and go spontaneously and require auscultation in several positions. Causes include myocardial infarction, uremia, connective tissue disease.	Left second intercostal space
Radiation	Right or left first and second intercostal spaces	Minimal.	Toward the left clavicle
Intensity	Soft to moderate. The hum is obliterated by pressure on the internal jugular vein.	Superficial sound of varying intensity that seems “close to the stethoscope.”	Usually loud, sometimes associated with a thrill
Quality	Humming, roaring	Scratchy, scraping, grating	Harsh, machinery-like
Pitch	Low (heard better with the <i>bell</i>)	High (heard better with the <i>diaphragm</i>)	Medium

REFERENCES

1. Minami Y, Kajimoto K, Sato N, et al. Third heart sound in hospitalised patients with acute heart failure: insights from the ATTEND study. *Int J Clin Pract*. 2015;69(8):820–828.
2. Shah SJ, Nakamura K, Marcus GM, et al. Association of the fourth heart sound with increased left ventricular end-diastolic stiffness. *J Card Fail*. 2008;14(5):431–436.

3. O’Gara P, Loscalzo J. Chapter 267: Physical examination of the cardiovascular system. In: Kasper DL, Fauci AS, Hauser SL, et al. *Harrison’s Principles of Internal Medicine*. 19th ed. New York: McGraw-Hill; 2015.
4. Yancy CW, Jessup M, Bozkurt B, et al. 2013 AACF/AHA Guideline for the Management of Heart Failure. *J Am College Cardiol*. 2013;62:e148.
5. Vinayak AG, Levitt J, Gehlbach B, et al. Usefulness of the external jugular vein examination in detecting abnormal central venous pressure in critically ill patients. *Arch Int Med*. 2006;166(19):2132–2137.
6. Schorr R, Johnson K, Wan J, et al. The prognostic significance of asymptomatic carotid bruits in the elderly. *J Gen Intern Med*. 1998;13(2):86–90.
7. McConaghy JR, Oza RS. Outpatient diagnosis of acute chest pain in adults. *Am Fam Physician*. 2013;87(3):177–182.
8. Mozaffarian D, Benjamin EJ, Go AS, et al. Heart disease and stroke statistics—2016 update: a report from the American Heart Association. *Circulation*. 2016;133(4):e38–e360.
9. O’Gara P, Kushner FG, Ascheim DD, et al. 2013 ACCF/AHA Guideline for the management of ST-elevation myocardial infarction: a report of the American College of Cardiology Foundation/American Heart Association Task Force on Practice Guidelines. *J Am College Cardiol*. 2013;61(4):e78–e140.
10. Abrams J. Chronic stable angina. *N Engl J Med*. 2005;352(24):2524–2533.
11. Braverman AC. Aortic dissection: prompt diagnosis and emergency treatment are critical. *Cleve Clin J Med*. 2011;78(10):685–696.
12. Crea F, Carnici PG, Bairey Merz CN. Coronary microvascular dysfunction: an update. *Eur Heart J*. 2014;35(17):1101–1111.
13. Canto JG, Rogers WJ, Goldberg RJ, et al. Association of age and sex with myocardial infarction symptom presentation and in-hospital mortality. *JAMA*. 2012;307(8):813–822.
14. Goldman L, Kirtane AJ. Triage of patient with acute chest syndrome and possible cardiac ischemia: the elusive search for diagnostic perfection. *Ann Intern Med*. 2003;139(12):987–995.
15. Writing Group Members, Mozaffarian D, Benjamin EJ, et al. American Heart Association Statistics Committee; Stroke Statistics Subcommittee. Executive Summary: Heart Disease and Stroke Statistics—2016 Update: A Report from the American Heart Association. *Circulation*. 2016;133(4):447–454.
16. Wilson JF. In the clinic. Stable ischemic heart disease. *Ann Intern Med*. 2014;160(1):ITC1–16; quiz ITC1–16.
17. Ashley KE, Geraci SA. Ischemic heart disease in women. *South Med J*. 2013;106(7):427–433.
18. Cho S, Atwood JE. Peripheral edema. *Am J Med*. 2002;113(7):580–586.
19. Clark AL, Cleland JG. Causes and treatment of oedema in patients with heart failure. *Nat Rev Cardiol*. 2013;10(3):156–170.
20. Shah MG, Cho S, Atwood JE, et al. Peripheral edema due to heart disease: diagnosis and outcome. *Clin Cardiol*. 2006;29(1):31–35.
21. Clark D 3rd, Ahmed MI, Dell’italia LJ, et al. An argument for reviving the disappearing skill of cardiac auscultation. *Cleve Clin J Med*. 2012;79(8):536–537, 544.

22. Markel H. The stethoscope and the art of listening. *N Engl J Med*. 2006;354(6):551–553.
23. Vukanovic-Criley JM, Hovanesyan A, Criley SR, et al. Confidential testing of cardiac examination competency in cardiology and noncardiology faculty and trainees: a multicenter study. *Clin Cardiol*. 2010;33(12):738–745.
24. Wayne DB, Butter J, Cohen ER, et al. Setting defensible standards for cardiac auscultation skills in medical students. *Acad Med*. 2009;84(10 Suppl):S94–S96.
25. Marcus G, Vessey J, Jordan MV, et al. Relationship between accurate auscultation of a clinically useful third heart sound and level of experience. *Arch Intern Med*. 2006;166(6):617–622.
26. Johri AM, Durbin J, Newbigging J, et al. Canadian Society of Echocardiography Cardiac Point of Care Ultrasound Committee. Cardiac Point-of-Care Ultrasound: State of the Art in Medical School Education. *J Am Soc Echocardiogr*. 2018;31(7):749–760.
27. McGee S. *Evidence-based Physical Diagnosis*. 4th ed. Philadelphia, PA: Saunders; 2018.
28. The Rational Clinical Examination Series. *JAMA*. Available at <http://jamaevidence.mhmedical.com/book.aspx?bookID=845>. Accessed July 5, 2018.
29. Pickering TG, Hall JE, Appel LJ, et al. Recommendations for blood pressure measurement in humans and experimental animals: part 1: blood pressure measurement in humans: a statement for professionals from the Subcommittee of Professional and Public Education of the American Heart Association Council on High Blood Pressure Research. *Circulation*. 2005;111(5):697–716.
30. Powers BJ, Olsen MK, Smith VA, et al. Measuring blood pressure for decision making and quality reporting: where and how many measures? *Ann Intern Med*. 2011;154(12):781–788.
31. Appel LJ, Miller ER 3rd, Charleston J. Improving the measurement of blood pressure: is it time for regulated standards? *Ann Intern Med*. 2011;154(12):838–840.
32. Whelton PK, Carey RM, Aronow WS, et al. 2017 ACC/AHA/AAPA/ABC/ACPM/AGS/APhA/ASH/ASPC/NMA/PCNA Guideline for the Prevention, Detection, Evaluation, and Management of High Blood Pressure in Adults: A Report of the American College of Cardiology/American Heart Association Task Force on Clinical Practice Guidelines. *Hypertension*. 2018;71(6):e13–e115.
33. Guarracino F, Ferro B, Forfori F, et al. Jugular vein distensibility predicts fluid responsiveness in septic patients. *Crit Care*. 2014;18(6):647.
34. Chua Chiao JM, Parikh NI, Fergusson DJ. The jugular venous pressure revisited. *Cleve Clin J Med*. 2013;80(10):638–644.
35. Cook DJ, Simel DL. The rational clinical examination. Does this patient have abnormal central venous pressure? *JAMA*. 1996;275(8):630–634.
36. Davison R, Cannon R. Estimation of central venous pressure by examination of jugular veins. *Am Heart J*. 1974;87(3):279–282.
37. Constant J. Using internal jugular pulsations as a manometer for right atrial pressure measurements. *Cardiology*. 2000;93(1–2):26–30.
38. Omar HR, Guglin M. Clinical and prognostic significance of positive hepatjugular reflux on discharge in acute heart failure: insights from the ESCAPE trial. *Biomed Res Int*. 2017;2017:5734749.
39. McGee S. Chapter 36: Inspection of the neck veins. In: *Evidence-based Physical Diagnosis*. 4th ed. Philadelphia, PA: Saunders; 2018.

40. Seth R, Magner P, Matzinger F, et al. How far is the sternal angle from the mid-right atrium? *J Gen Intern Med*. 2002;17(11):852–856.
41. Yancy CW, Jessup M, Bozkurt B, et al. American College of Cardiology Foundation; American Heart Association Task Force on Practice Guidelines. 2013 ACCF/AHA guideline for the management of heart failure: a report of the American College of Cardiology Foundation/American Heart Association Task Force on Practice Guidelines. *J Am Coll Cardiol*. 2013;62(16):e147–e239.
42. Rame JE, Dries DL, Drazner MH. The prognostic value of the physical examination in patients with chronic heart failure. *Congest Heart Fail*. 2003;9(3):170–175, 178.
43. Drazner MH, Rame E, Stevenson LW, et al. Prognostic importance of elevated jugular venous pressure and a third heart sound in patients with heart failure. *N Engl J Med*. 2001;345(8):574–581.
44. Badgett RG, Lucey CR, Muirow CD. Can the clinical examination diagnose left-sided heart failure in adults? *JAMA*. 1997;277(21):1712–1719.
45. Straka C, Ying J, Kong FM, et al. Review of evolving etiologies, implications and treatment strategies for the superior vena cava syndrome. *Springerplus*. 2016;5:229.
46. Barst RJ, Ertel SI, Beghetti M, et al. Pulmonary arterial hypertension: a comparison between children and adults. *Eur Respir J*. 2011;37(3):665–677.
47. LeWinter MM. Clinical practice. Acute pericarditis. *N Engl J Med*. 2014;371(25):2410–2416.
48. Meyer T, Shih J, Aurigemma G. In the clinic. Heart failure with preserved ejection fraction (diastolic dysfunction). *Ann Intern Med*. 2013;158(1):ITC5–1–ITC5–15; quiz ITC5–16.
49. Sandercock PA, Kavvadia E. The carotid bruit. *Pract Neurol*. 2002;2:221.
50. Ratchford EV, Jin Z, Di Tullio MR, et al. Carotid bruit for detection of hemodynamically significant carotid stenosis: the Northern Manhattan Study. *Neurol Res*. 2009;31(7):748–752.
51. Sauve JS, Laupacis A, Feagan B, et al. Does this patient have a clinically important carotid bruit? *JAMA*. 1993;270(23):2843–2845.
52. Brott TG, Halperin JL, Abbara S, et al. 2011 ASA/ACCF/AHA/AANN/AANS/ACR/ASNR/CNS/SAIP/SCAI/SIR/SNIS/SVM/SVS guideline on the management of patients with extracranial carotid and vertebral artery disease: executive summary: a report of the American College of Cardiology Foundation/American Heart Association Task Force on Practice Guidelines, and the American Stroke Association, American Association of Neuroscience Nurses, American Association of Neurological Surgeons, American College of Radiology, American Society of Neuroradiology, Congress of Neurological Surgeons, Society of Atherosclerosis Imaging and Prevention, Society for Cardiovascular Angiography and Interventions, Society of Interventional Radiology, Society of NeuroInterventional Surgery, Society for Vascular Medicine, and Society for Vascular Surgery. *J Am Coll Cardiol*. 2011;57(8):1002–1044.
53. McGee S. Chapter 38: Palpation of the heart. In: *Evidence-based Physical Diagnosis*. 4th ed. Philadelphia, PA: Saunders; 2018.
54. Nishimura RA, Otto CM, Bonow RO, et al; American College of Cardiology/American Heart Association Task Force on Practice Guidelines. 2014 AHA/ACC guideline for the management of patients with valvular heart disease: a report of the American College of Cardiology/American Heart Association Task Force on Practice Guidelines. *J Am Coll Cardiol*. 2014;63(22):e57–e185.
55. Michaels AD, Khan FU, Moyers B. Experienced clinicians improve detection of third and fourth heart sounds by viewing acoustic cardiography. *Clin Cardiol*. 2010;33(3):E36–E42.

56. Chizner MA. Cardiac auscultation: rediscovering the lost art. *Curr Probl Cardiol.* 2008;33(7):326–408.
57. Pessel C, Bonanno C. Valve disease in pregnancy. *Semin Perinatol.* 2014;34(5):273–284.
58. Levine SA. Notes on the gradation of the intensity of cardiac murmurs. *JAMA.* 1961;177:261.
59. Freeman RA, Levine SA. The clinical significance of the systolic murmur: a study of 1000 consecutive “non-cardiac” cases. *Ann Intern Med.* 1933;6:1371.
60. Lilly LS. Ch2, The cardiac cycle: mechanisms of heart sounds and murmurs. In: *Pathophysiology of Heart Disease: A Collaborative Project of Medical Students and Faculty.* 6th ed. Lippincott Williams & Wilkins; 2016.
61. McGee S. Etiology and diagnosis of systolic murmurs in adults. *Am J Med.* 2010;123(10):913–921.
62. McGee S. Chapter 43: Heart murmurs: general principles. In: *Evidence-based Physical Diagnosis.* 4th ed. Philadelphia, PA: Saunders; 2018.
63. Lembo NJ, Dell’Italia LJ, Crawford MH, et al. Bedside diagnosis of systolic murmurs. *N Engl J Med.* 1988;318(24):1572–1578.
64. Felker GM, Cuculich PS, Gheorghiade M. The Valsalva maneuver: a bedside “biomarker” for heart failure. *Am J Med.* 2006;119(2):117–122.
65. Mar PL, Nwazue V, Black BK, et al. Valsalva maneuver in pulmonary arterial hypertension: susceptibility to syncope and autonomic dysfunction. *Chest.* 2016;149(5):1252–1260.
66. Cheng RK, Cox M, Neely ML, et al. Outcomes in patients with heart failure with preserved, borderline, and reduced ejection fraction in the Medicare population. *Am Heart J.* 2014;168(5):721–730.
67. Gheorghiade M, Vaduganathan M, Fonarow GC, et al. Rehospitalization for heart failure: problems and perspectives. *J Am Coll Cardiol.* 2013;61(4):391–403.
68. Benjamin EJ, Virani SS, Callaway CW, et al. Heart disease and stroke statistics-2018 update: a report from the American Heart Association. *Circulation.* 2018;137(12):e67–e492.
69. Grundy SM, Stone NJ, Bailey AL, et al. 2018
AHA/ACC/AACVPR/AAPA/ABC/ACPM/ADA/AGS/APhA/ASPC/NLA/PCNA guideline on the management of blood cholesterol: a report of the American College of Cardiology/American Heart Association Task Force on Clinical Practice Guidelines. *Circulation.* 2019;139(25):e1082–e1143.
70. Goff DC Jr, Lloyd-Jones DM, Bennett G, et al. 2013 ACC/AHA guideline on the assessment of cardiovascular risk: a report of the American College of Cardiology/American Heart Association Task Force on Practice Guidelines. *J Am Coll Cardiol.* 2014;63(25 Pt B):2935–2959.
71. Mosca L, Benjamin EJ, Berra K, et al. Effectiveness-based guidelines for the prevention of cardiovascular disease in women—2011 update: a guideline from the American Heart Association. *Circulation.* 2011;123(11):1243–1262.
72. Weber MA, Schiffrin EL, White WB, et al. Clinical practice guidelines for the management of hypertension in the community: a statement by the American Society of Hypertension and the International Society of Hypertension. *J Clin Hypertens (Greenwich).* 2014;16(1):14–26.
73. Meschia JF, Bushnell C, Boden-Albala B, et al. Guidelines for the primary prevention of stroke: a statement for healthcare professionals from the American Heart Association/American Stroke Association. *Stroke.* 2014;45(12):3754–3832.

74. Bushnell C, McCullough LD, Awad IA, et al. Guidelines for the prevention of stroke in women: a statement for healthcare professionals from the American Heart Association/American Stroke Association. *Stroke*. 2014;45(5):1545–1588.
75. Professional Practice Committee: Standards of Medical Care in Diabetes—2018. *Diabetes Care*. 2018;41(Suppl 1):S3.
76. Whelton PK, Carey RM, Aronow WS, et al. 2017 ACC/AHA/AAPA/ABC/ACPM/AGS/APhA/ASH/ASPC/NMA/PCNA Guideline for the Prevention, Detection, Evaluation, and Management of High Blood Pressure in Adults: Executive Summary: A Report of the American College of Cardiology/American Heart Association Task Force on Clinical Practice Guidelines. *Hypertension*. 2018;71(6):1269–1324.
77. American Heart Association. My Life Check-Life's Simple 7. Available at http://www.heart.org/HEARTORG/Conditions/My-Life-Check—Lifes-Simple-7_UCM_471453_Article.jsp#.W1Yyy-ZNmB. Accessed July 23, 2018.
78. Nascimento BR, Brant LC, Moraes DN, et al. Global health and cardiovascular disease. *Heart*. 2014;100(22):1743–1749.
79. Ford ES, Ajani UA, Croft JB, et al. Explaining the decrease in U.S. deaths from coronary disease, 1980–2000. *N Engl J Med*. 2007;356(23):2388–2398.
80. Jamal A, Phillips E, Gentzke AS, et al. Current Cigarette Smoking Among Adults—United States, 2016. *MMWR Morb Mortal Wkly Rep*. 2018;67(2):53–59.
81. Greenland P, Alpert JS, Beller GA, et al. 2010 ACCF/AHA guideline for assessment of cardiovascular risk in asymptomatic adults: executive summary: a report of the American College of Cardiology Foundation/American Heart Association Task Force on Practice Guidelines. *Circulation*. 2010;122(25):2748–2764.
82. Siu AL, U.S. Preventive Services Task Force. Behavioral and pharmacotherapy interventions for tobacco smoking cessation in adults, including pregnant women: U.S. Preventive Services Task Force Recommendation Statement. *Ann Intern Med*. 2015;163(8):622–634.
83. Lloyd-Jones DM, Hong Y, Labarthe D, et al. Defining and setting national goals for cardiovascular health promotion and disease reduction: the American Heart Association's strategic Impact Goal through 2020 and beyond. *Circulation*. 2010;121(4):586–613.
84. Eckel RH, Jakicic JM, Ard JD, et al. 2013 AHA/ACC guideline on lifestyle management to reduce cardiovascular risk: A report of the American College of Cardiology/American Heart Association Task Force on Practice Guidelines. *Circulation*. 2014;129(25 Suppl 2):S76–S99.
85. Sallis RE, Matuszak JM, Baggish AL, et al. Call to action on making physical activity assessment and prescription a medical standard of care. *Curr Sports Med Rep*. 2016;15(3):207–214.
86. U.S. Preventive Services Task Force. Obesity in Adults: Screening and Management. 2012. Available at <https://www.uspreventiveservicestaskforce.org/Page/Document/RecommendationStatementFinal/obesity-in-adults-screening-and-management>. Accessed July 25, 2018.
87. Jensen MD, Ryan DH, Apovian CM, et al. 2013 AHA/ACC/TOS guideline for the management of overweight and obesity in adults: a report of the American College of Cardiology/American Heart Association Task Force on Practice Guidelines and The Obesity Society. *J Am Coll Cardiol*. 2014;63(25 Pt B):2985–3023.

88. U.S. Preventive Services Task Force, Bibbins-Domingo K, Grossman DC, et al. Statin use for the primary prevention of cardiovascular disease in adults: U.S. Preventive Services Task Force Recommendation Statement. *JAMA*. 2016 ;316(19):1997–2007.
89. Goldstein LB, Bushnell CD, Adams RJ, et al. Guidelines for the primary prevention of stroke: a guideline for healthcare professionals from the American Heart Association/American Stroke Association. *Stroke*. 2011;42(2):517–584.
90. Yadlowsky S, Hayward RA, Sussman JB, et al. Clinical implications of revised pooled cohort equations for estimating atherosclerotic cardiovascular disease risk. *Ann Intern Med*. 2018;169(1):20–29.
91. Office of the Surgeon General. *The Health Consequences of Smoking—50 Years of Progress. A Report of the Surgeon General*. Rockville, MD: Public Health Service; 2014. Available at <http://www.surgeongeneral.gov/library/reports/50-years-of-progress/full-report.pdf>. Accessed July 25, 2018.
92. Adams KF, Schatzkin A, Harris TB, et al. Overweight, obesity, and mortality in a large prospective cohort of persons 50 to 71 years old. *N Engl J Med*. 2006;355(8):763–778.
93. McGee DL; Diverse Populations Collaboration. Body mass index and mortality: a meta-analysis based on person-level data from twenty-six observational studies. *Ann Epidemiol*. 2005;15(2):87–97.
94. Institute of Medicine of the National Academies. *Leading Health Indicators for Healthy People 2020. Letter Report*. Washington, DC; 2011. Available at <http://www.iom.edu/~media/Files/Report%20Files/2011/Leading-Health-Indicators-for-Healthy-People-2020/Leading%20Health%20Indicators%202011%20R>. Accessed July 25, 2018.
95. Norcross JC, Prochaska JO. Using the stages of change. *Harv Ment Health Lett*. 2002;18(11):5–7.
96. LeFevre M, U.S. Preventive Services Task Force. Behavioral counseling to promote a healthful diet and physical activity for cardiovascular disease prevention in adults with cardiovascular risk factors: U.S. Preventive Services Task Force Recommendation Statement. *Ann Intern Med*. 2014;161(8):587–593.
97. Low PA, Tomalia VA. Orthostatic hypotension: mechanisms, causes, management. *J Clin Neurol*. 2015;11(3):220–226.
98. American College of Physicians. Syncope. In: *General Internal Medicine, Medical Knowledge Self-Assessment Program (MKSAP) 16*. Philadelphia, PA: American College of Physicians; 2012:45.
99. Freeman R, Wieling W, Axelrod FB, et al. Consensus statement on the definition of orthostatic hypotension, neutrally mediated syncope and the postural tachycardia syndrome. *Clin Auton Res*. 2011;21(2):69–72.
100. Vijayan J, Sharma VK. Neurogenic orthostatic hypotension—management update and role of droxidopa. *Ther Clin Risk Manag*. 2015;8:915–923.
101. Chen LY, Benditt DG, Shen WK. Management of syncope in adults: an update. *Mayo Clin Proc*. 2008;83(11):1280–1293.
102. McGee S. Chapter 40: Miscellaneous heart sounds. In: *Evidence-based Physical Diagnosis*. 3rd ed. Philadelphia, PA: Saunders; 2012:345.

103. Kari FA, Beyersdorf F, Siepe M. Pathophysiological implications of different bicuspid aortic valve configurations. *Cardiol Res Pract*. 2012;2012:735829.
104. Siu SC, Silversides CK. Bicuspid aortic valve disease. *J Am Coll Cardiol*. 2010;55(25):2789–2800.
105. Topilsky Y, Michelena H, Bichara V, et al. Mitral valve prolapse with mid-late systolic mitral regurgitation: pitfalls of evaluation and clinical outcome compared with holosystolic regurgitation. *Circulation*. 2012;125(13):1643–1651.
106. Foster E. Clinical practice. Mitral regurgitation due to degenerative mitral-valve disease. *N Engl J Med*. 2010;363(2):156–165.
107. Hayek E, Gring CN, Griffin BP. Mitral valve prolapse. *Lancet*. 2005;365(9458):507–518.
108. Shah SJ, Marcus GM, Gerber IL, et al. Physiology of the third heart sound: novel insights from Doppler imaging. *J Am Soc Echocardiogr*. 2008;21(4):394–400.
109. Shah SJ, Michaels AD. Hemodynamic correlates of the third heart sound and systolic time intervals. *Congest Heart Fail*. 2006;12(4 suppl 1):8–13.
110. McGee S. Chapter 39: The third and fourth heart sounds. In: *Evidence-based Physical Diagnosis*. 3rd ed. Philadelphia, PA: Saunders; 2012:341.
111. Otto CM, Prendergast B. Aortic-valve stenosis—from patients at risk to severe valve obstruction. *N Engl J Med*. 2014;371(8):744–756.
112. Manning WJ. Asymptomatic aortic stenosis in the elderly: a clinical review. *JAMA*. 2013;310(14):1490–1497.
113. Ho CY. Hypertrophic cardiomyopathy in 2012. *Circulation*. 2012;125(11):1432–1438.
114. Fitzgerald KP, Lim MJ. The pulmonary valve. *Cardiol Clin*. 2011;29(2):223–227.
115. Asgar AW, Mack MJ, Stone GW. Secondary mitral regurgitation in heart failure: pathophysiology, prognosis, and therapeutic considerations. *J Am Coll Cardiol*. 2015;65(12):1231–1248.
116. Bonow RO. Chronic mitral regurgitation and aortic regurgitation: have indications for surgery changed? *J Am Coll Cardiol*. 2013;61(7):693–701.
117. Enriquez-Sarano M, Akins CW, Vahanian A. Mitral regurgitation. *Lancet*. 2009;373(9672):1382–1394.
118. Irwin RB, Luckie M, Khattar RS. Tricuspid regurgitation: contemporary management of a neglected valvular lesion. *Postgrad Med J*. 2010;86(1021):648–655.
119. Mutlak D, Aronson D, Lessick J, et al. Functional tricuspid regurgitation in patients with pulmonary hypertension: is pulmonary artery pressure the only determinant of regurgitation severity? *Chest*. 2009;135(1):115–121.
120. McGee S. Chapter 44: Miscellaneous heart sounds. In: *Evidence-based Physical Diagnosis*. 3rd ed. Philadelphia, PA: Saunders; 2012:394.
121. McGee S. Chapter 43: Aortic regurgitation. In: *Evidence-based Physical Diagnosis*. 3rd ed. Philadelphia, PA: Saunders; 2012:379.
122. Maganti K, Rigolin VH, Sarano ME, et al. Valvular heart disease: diagnosis and management. *Mayo Clin Proc*. 2010;85(5):483–500.
123. Enriquez-Serano M, Tajik AJ. Clinical practice. Aortic regurgitation. *N Engl J Med*. 2004;351(15):1539–1546.

124. Babu AN, Kymes SM, Carpenter Fryer SM. Eponyms and the diagnosis of aortic regurgitation: what says the evidence? *Ann Intern Med.* 2003;138(9):736–742.
125. McGee S. Chapter 45: Disorders of the pericardium. In: *Evidence-based Physical Diagnosis*. 3rd ed. Philadelphia, PA: Saunders; 2012:400.

CHAPTER 17

Peripheral Vascular System

The Bates' suite offers these additional resources to enhance learning and facilitate understanding of this chapter:

- *Bates' Pocket Guide to Physical Examination and History Taking*, 9th edition
- *Bates' Visual Guide to Physical Examination* (Vol. 11: Peripheral Vascular System)
- thePoint online resources, for students and instructors:
<http://thepoint.lww.com>

ANATOMY AND PHYSIOLOGY

Arterial System

Arteries contain three concentric layers of tissue: the *intima*, the *media*, and the *adventitia* (Figs. 17-1 and 17-2). The internal elastic membrane borders the intima and the media; the external elastic membrane separates the media from the adventitia.

Atherosclerosis is a chronic inflammatory disease initiated by injury (i.e., smoking or hypertension) to vascular endothelial cells, provoking atheromatous plaque formation.

Intima.

The innermost layer of all blood vessels is the intima, a single continuous lining of endothelial cells with remarkable metabolic properties.¹ Atherosclerotic plaque formation begins in the intima, where circulating cholesterol particles, especially low-density lipoproteins (LDLs), are

exposed to proteoglycans from the extracellular matrix, undergo oxidative modification, and trigger a local inflammatory response that attracts mononuclear phagocytes (Box 17-1). Once in the intima, phagocytes mature into macrophages, ingest lipids, and become *foam cells* that develop into fatty streaks.

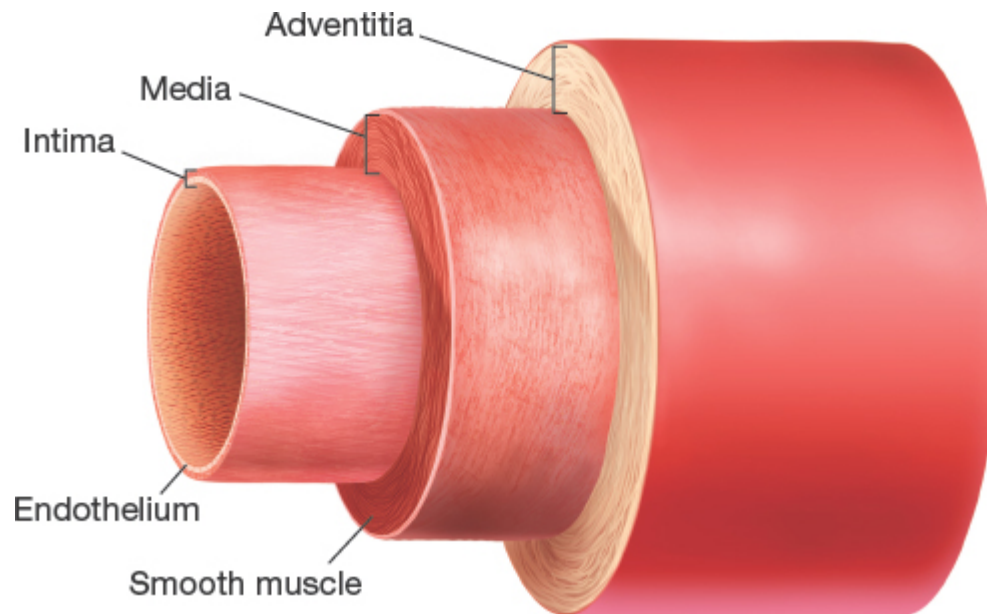

FIGURE 17-1. Anatomy of arteries.

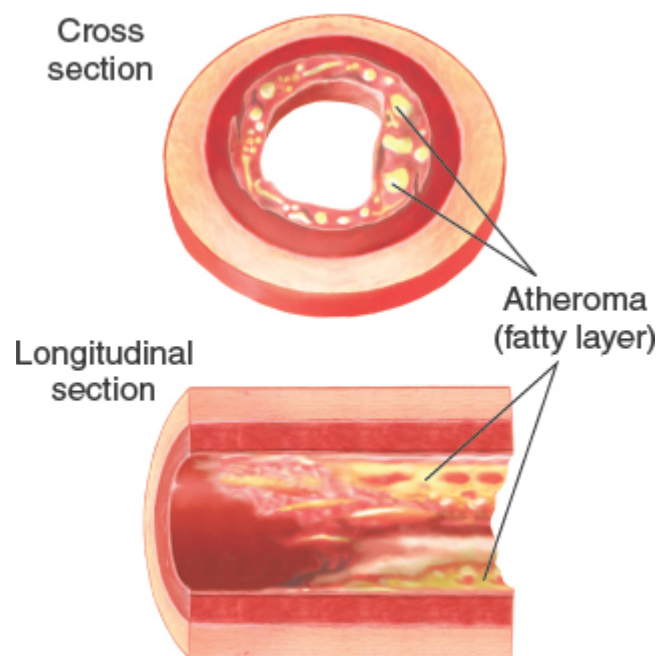

FIGURE 17-2. Atherosclerotic plaque.

Box 17-1. Atherosclerotic Plaque Formation

- In atherosclerotic plaques, there is a proliferation of smooth muscle cells and extracellular matrix that breaches the endothelial lining.
- Atherosclerotic plaques contain a fibrous cap of smooth muscle cells that overlies a necrotic lipid-rich core, vascular cells, and a wide range of immune cells and prothrombotic molecules.
- Inflammatory mediators that alter collagen repair and cap fibrosis are increasingly implicated in plaque rupture and plaque erosion, which expose thrombogenic factors in the plaque core to coagulation factors in the blood, resulting in overlying thrombus formation.
- If in the coronary arteries, these thrombi can result in acute myocardial infarction. If in the carotid arteries, the thrombi can dislodge and travel to the brain, resulting in stroke.

There is increasing emphasis on plaque activation, in addition to luminal stenosis, as a major precipitant of ischemia and infarction.²⁻⁴

Media.

The media is composed of smooth muscle cells with elastic properties to accommodate blood pressure and flow. Its inner and outer boundaries consist of elastic fibers, or elastin, and are called *internal* and *external elastic laminae*, or membranes. The media receives its blood supply from small blood vessels called the *vasa vasorum*.

Adventitia.

The outer layer of the artery is the adventitia, the connective tissue containing nerve fibers and the *vasa vasorum*.

Arterial Branching.

Arteries must respond to the variations in cardiac output during systole and diastole. Their anatomy and size vary according to their distance from the heart. The aorta and its immediate branches are large, highly elastic arteries, such as the common carotid and iliac arteries. These arteries course into medium-sized muscular arteries, such as the coronary and renal arteries. The elastic recoil and smooth muscle contraction and relaxation in the media of large- and medium-sized arteries contribute to the propagation of blood flow and arterial pulsatile flow. Medium-sized arteries divide into small arteries less than 2 mm in diameter and even smaller arterioles with diameters from 20 to 100 μm (sometimes termed “microns”). *Arterioles* are known as the

“resistance vessels,” as their smooth muscle tone is a principal determinant of *systemic vascular resistance*, a major component of blood pressure. From the arterioles, blood flows into the vast network of *capillaries*, each the diameter of a single red blood cell, only 7 to 8 μm across. Capillaries have an endothelial cell lining, but no media, facilitating rapid diffusion of oxygen and carbon dioxide.

If an artery is obstructed, anastomoses between branching networks of smaller arteries can increase in size over time to form collateral circulation that perfuses structures distal to the occlusion.

Arterial Pulses.

Arterial pulses are palpable in arteries lying close to the body surface.

Pulses in the Arms and Hands. In the arms, locate pulsations in the arteries shown in [Figure 17-3](#):

- The *brachial artery* at the bend of the elbow just medial to the biceps tendon
- The *radial artery* on the lateral flexor surface
- The *ulnar artery* on the medial flexor surface, although overlying tissues may obscure pulsations in the ulnar artery

Two vascular arches within the hand interconnect the radial and ulnar arteries, doubly protecting circulation to the hand and fingers from arterial occlusion.

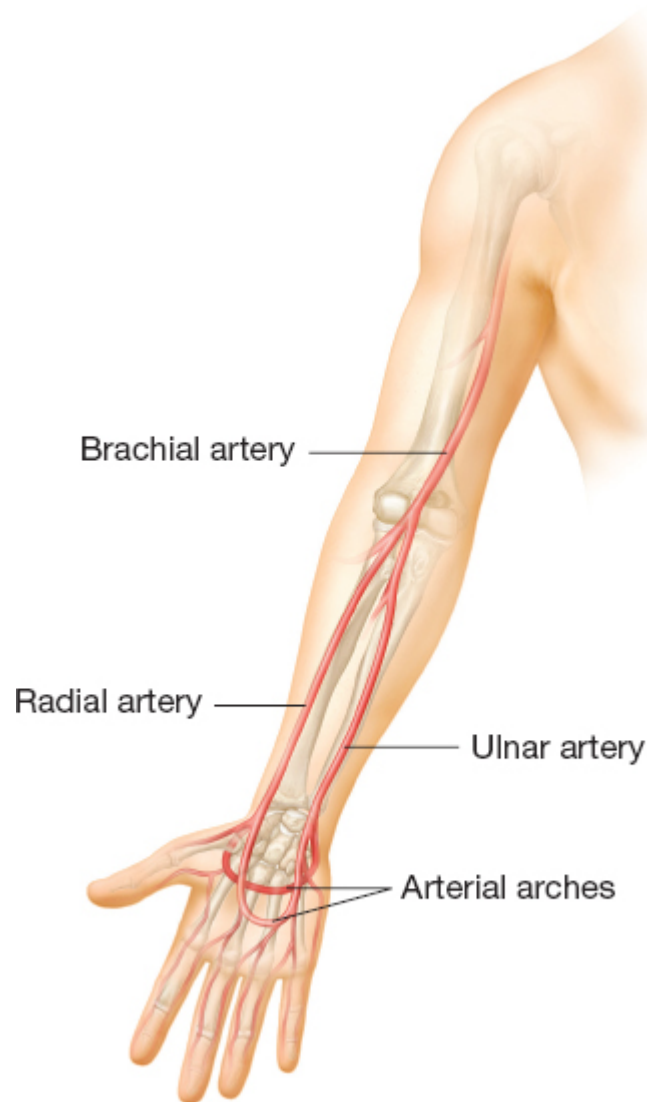

FIGURE 17-3. Arteries of the arm.

Pulses in the Abdomen. In the abdomen, locate the pulsations of the *aorta* in the epigastrium ([Fig. 17-4](#)). Not palpable are its three important deeper branches, the celiac trunk and the superior and inferior mesenteric arteries, which perfuse the important organs of the abdominal cavity.

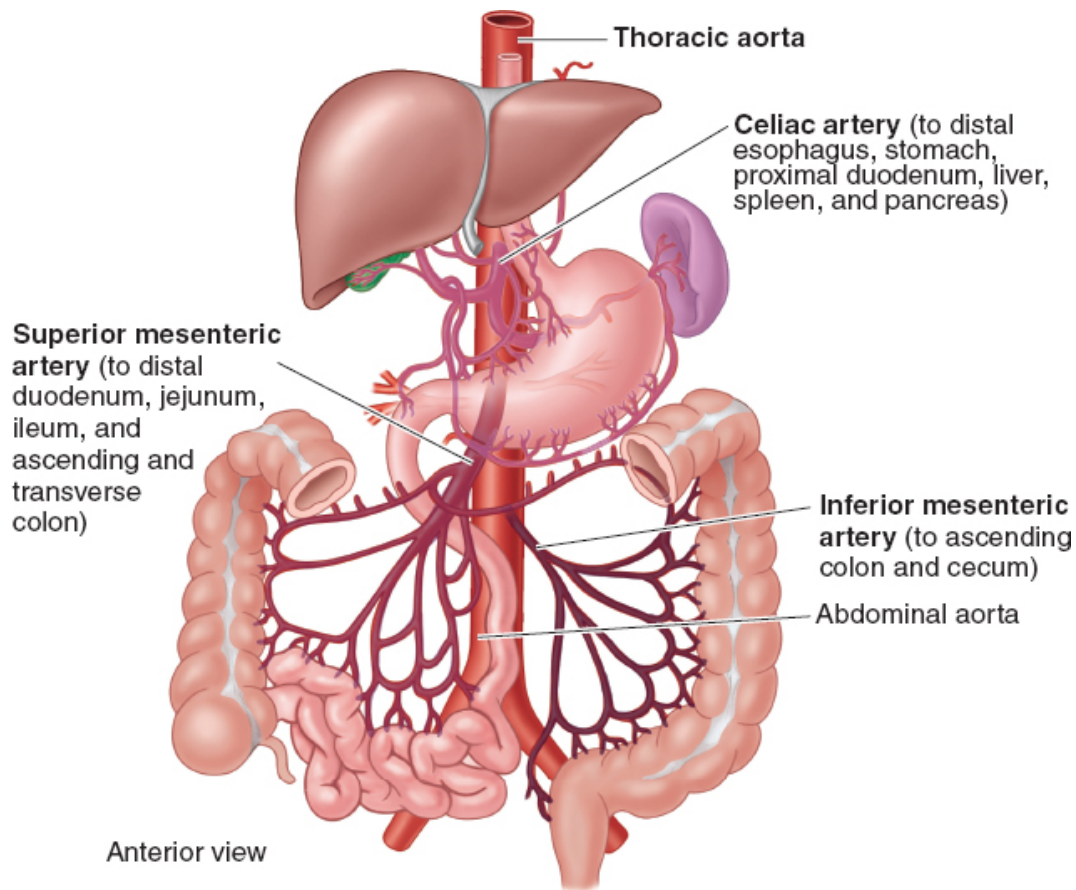

FIGURE 17-4. Abdominal aorta and its branches.

- Celiac trunk: esophagus, stomach, proximal duodenum, liver, gallbladder, pancreas, spleen (foregut)
- Superior mesenteric artery: small intestine—jejunum, ileum, cecum; large intestine—ascending and transverse colon, right splenic flexure (midgut)
- Inferior mesenteric artery: large intestine—descending and sigmoid colon, proximal rectum (hindgut)

Pulses in the Legs. As shown in [Figure 17-5](#), in the legs, palpate pulsations in:

- The *femoral artery* just below the inguinal ligament, midway between the anterior superior iliac spine and the symphysis pubis
- The *popliteal artery*, an extension of the femoral artery that passes medially behind the femur, palpable just behind but deep in the knee

- The *posterior tibial (PT) artery* that lies behind the medial malleolus of the ankle; an interconnecting arch between its two chief arterial branches protects circulation to the foot
- The *dorsalis pedis (DP) artery* on the dorsum of the foot just lateral to the extensor tendon of the big toe

Despite the rich collateral network that protects the three abdominal branches against hypoperfusion, occlusion of the mesenteric arteries can result in acute mesenteric ischemia, a potentially life-threatening condition.

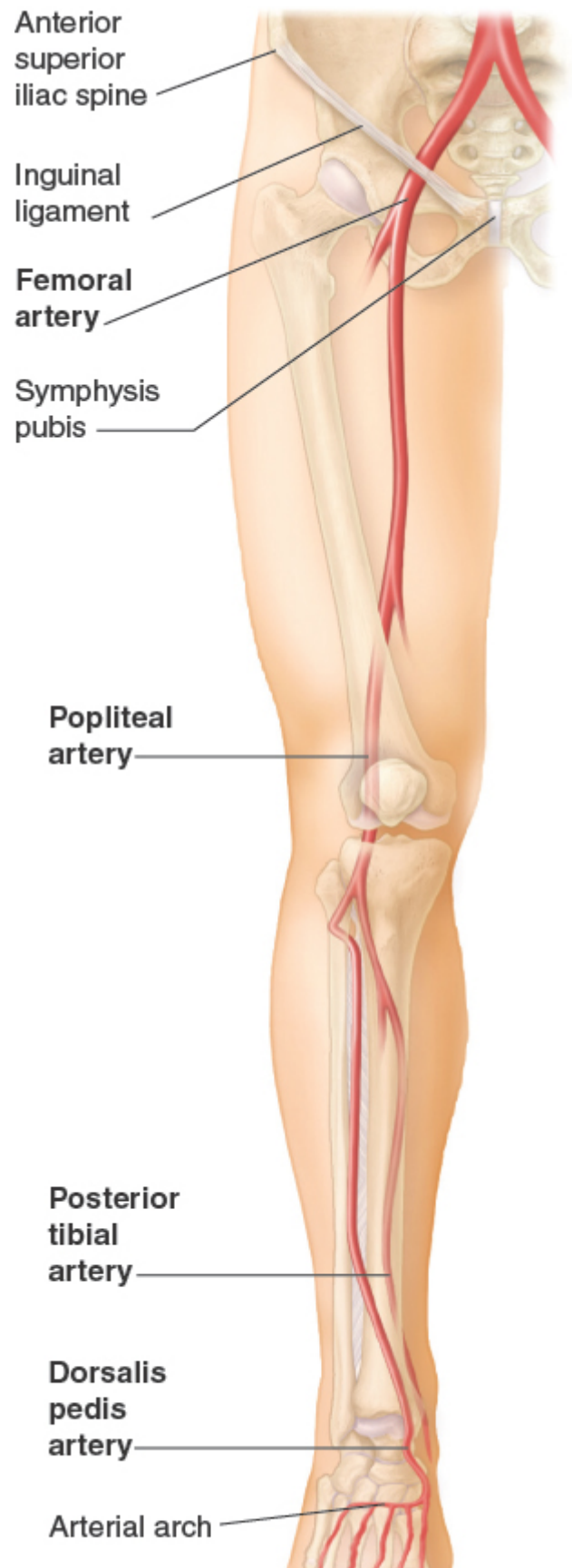

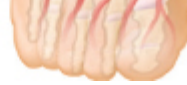

FIGURE 17-5. Arteries of the leg.

Venous System

Unlike arteries, veins are thin walled and highly distensible, with a capacity for containing up to two-thirds of circulating blood flow. The venous intima consists of nonthrombogenic endothelium. The peripheral veins contain *unidirectional valves* that promote venous return to the heart. The media contains circumferential rings of elastic tissue and smooth muscle that change vein caliber in response to even minor changes in venous pressure. The smallest veins, or *venules*, drain capillary beds and form interconnecting venous plexuses, such as the prostatic and the rectal venous plexuses.

Veins from the arms, upper trunk, and head and neck drain into the *superior vena cava*, which empties into the right atrium. Veins from the abdominal wall, liver, lower trunk, and legs drain into the *inferior vena cava*. Veins from the abdominal viscera drain into the *portal vein*, which drains through the liver. The portal vein, at the confluence of the nutrient-rich superior mesenteric and splenic veins, supplies ~75% of the blood flow to the liver, supplemented by oxygenated blood from the hepatic artery. Blood from these vessels flows into the hepatic sinusoids, then drains into the hepatic veins that empty into the inferior vena cava. **Because of their weaker wall structure, the leg veins are susceptible to irregular dilatation, compression, ulceration, and invasion by tumors, and, as such they warrant special attention.**

Deep and Superficial Venous Systems of the Legs.

The deep veins of the legs carry approximately 90% of the venous return from the lower extremities. They are well supported by surrounding tissues. In contrast, the superficial veins are subcutaneous, with relatively poor tissue support (Fig. 17-6).

They include:

- The *great saphenous vein*, which originates on the dorsum of the foot, passes just anterior to the medial malleolus, continues up the medial

aspect of the leg, and joins the femoral vein of the deep venous system below the inguinal ligament

- The *small saphenous vein*, which begins on the lateral side of the foot, passes upward along the posterior calf, and joins the deep venous system in the popliteal fossa

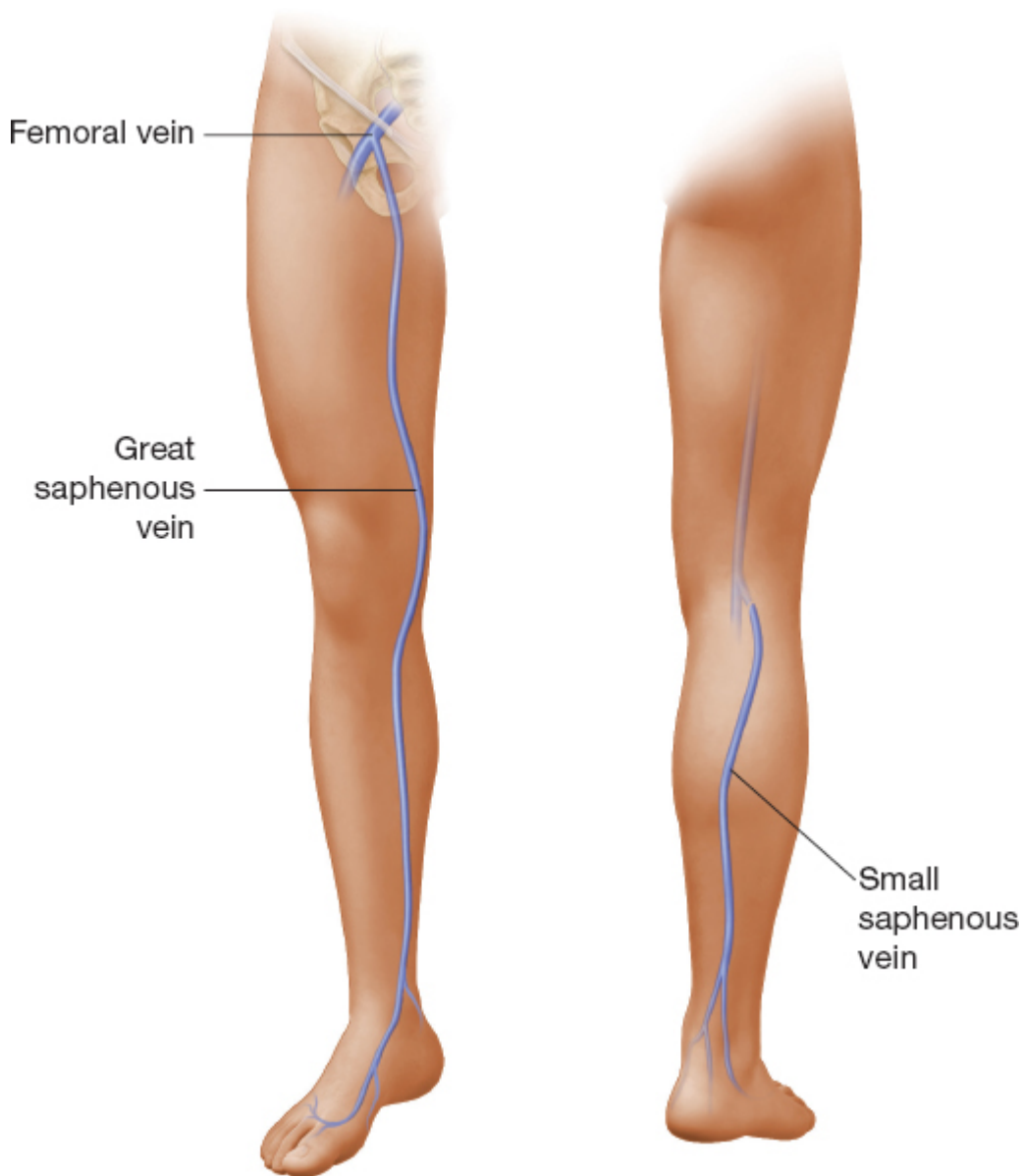

FIGURE 17-6. Superficial veins of the leg.

Anastomotic veins connect the two saphenous veins and are readily visible when dilated. *Bridging or perforating veins* connect the superficial system

with the deep system (Fig. 17-7).

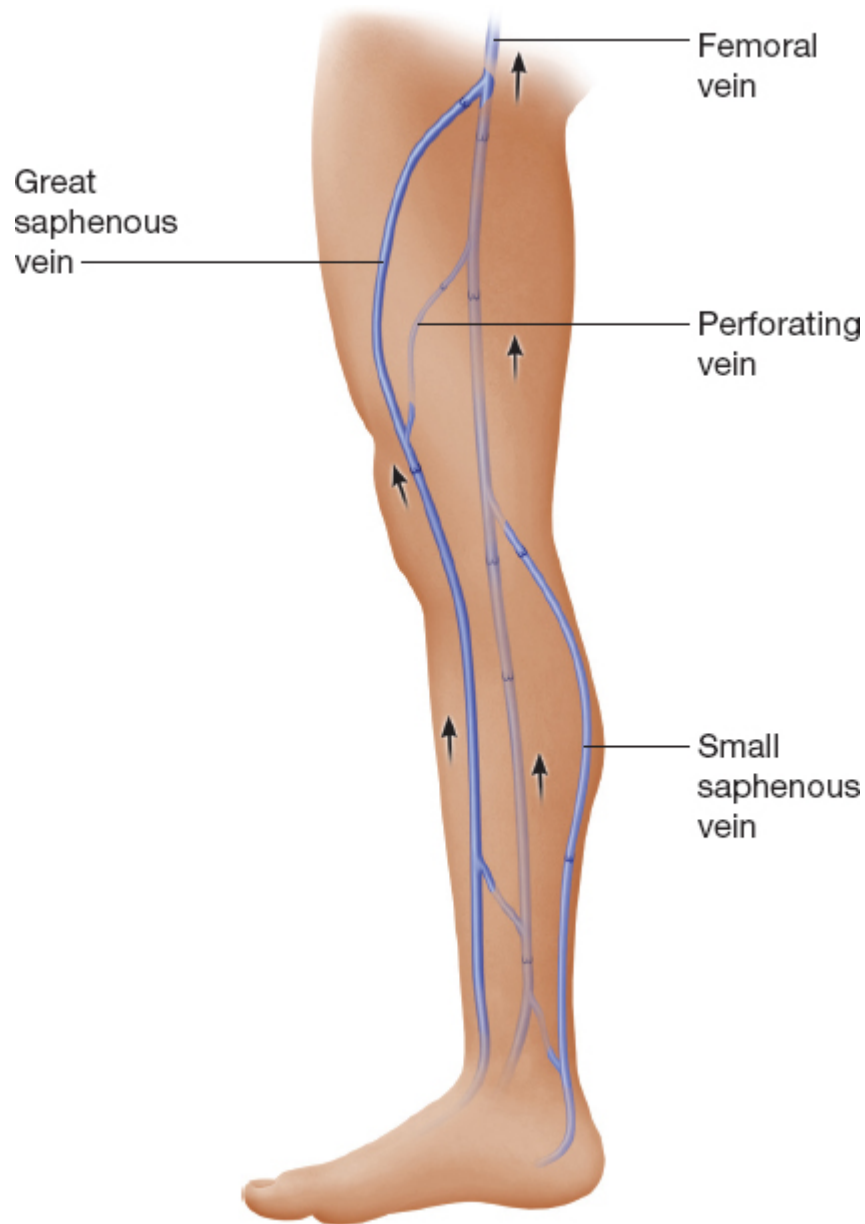

FIGURE 17-7. Deep, superficial, and perforating veins of the leg.

When competent, the one-way valves of the deep, superficial, and perforating veins propel blood toward the heart, preventing pooling, venous stasis, and backward flow. Additionally, contraction of the calf muscles during walking serves as a venous pump, also propelling blood upward against gravity.

Lymphatic System

The lymphatic system is an extensive vascular network that drains lymph fluid from body tissues and returns it to the venous circulation. Networks of lymphatic capillaries, the *lymphatic plexuses*, originate in the extracellular spaces, where the capillaries collect tissue fluid, plasma proteins, cells, and cellular debris via their porous endothelium. The lymphatic capillaries continue centrally as thin vascular channels, then as collecting ducts, and empty into the major veins at the neck. The *right lymphatic duct* drains fluid from the right side of the head, neck, thorax, and right upper limb and empties into the junction of the right internal jugular and the right subclavian veins. The *thoracic duct* collects lymph fluid from the rest of the body and empties into the junction of the left internal jugular and the left subclavian veins. Lymph fluid transported through these channels is filtered through lymph nodes interposed along the way.

Lymph Nodes.

Lymph nodes are round, oval, or bean-shaped structures that vary in size according to their location. Some lymph nodes, such as the preauricular nodes, if palpable at all, are typically very small. The inguinal nodes, by contrast, are relatively larger—often 1 cm in diameter and occasionally even 2 cm in an adult. [In addition to its vascular functions, the lymphatic system plays an important role in the body's immune system.](#) Cells within the lymph nodes engulf cellular debris and bacteria and produce antibodies. Only the superficial lymph nodes are accessible to physical examination. These include the cervical nodes (p. 343), the axillary nodes (p. 594), and nodes in the arms and legs.

Recall that the axillary lymph nodes drain most of the arm ([Fig. 17-8](#)). Lymphatics from the ulnar surface of the forearm and hand, the third and fourth fingers, and the adjacent surface of the middle finger, however, drain first into the epitrochlear nodes. These are located on the medial surface of the arm approximately 3 cm above the elbow. Lymphatics from the rest of the arm drain primarily into the axillary nodes. Some lymph fluid may go directly to the infraclavicular nodes.

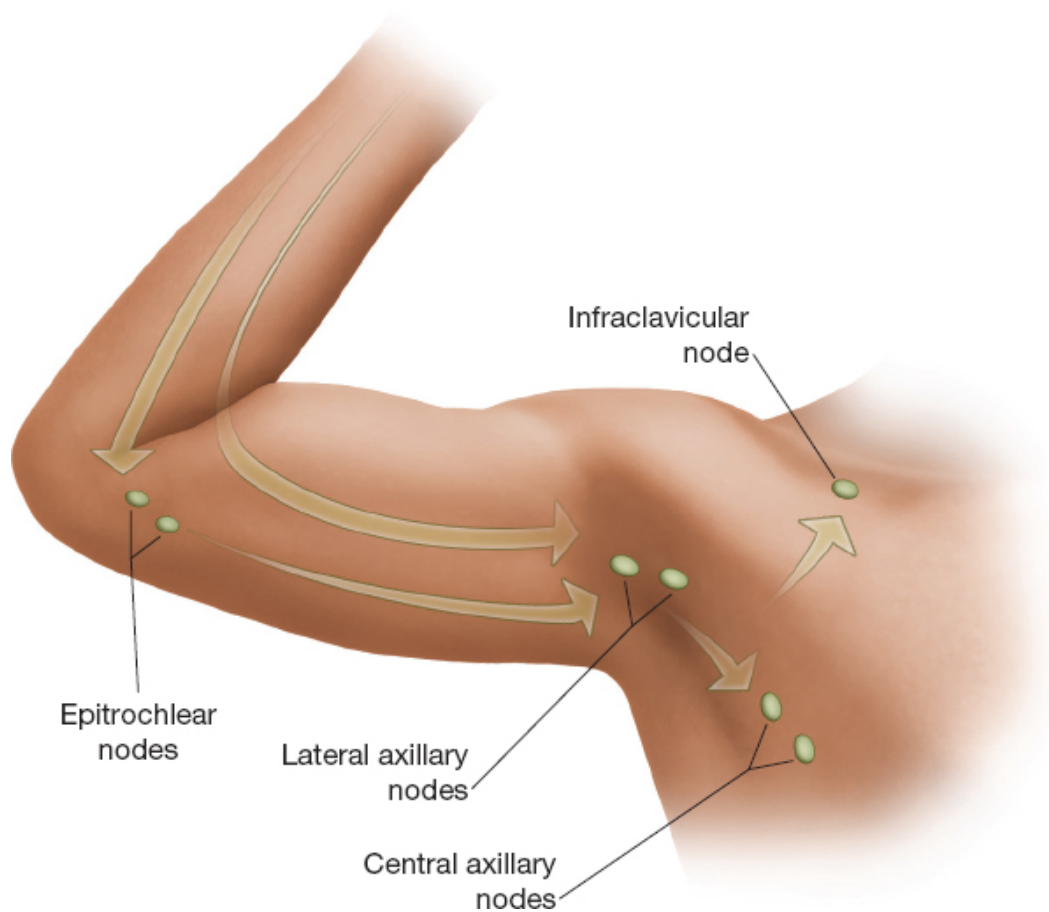

FIGURE 17-8. Lymph nodes of the arm.

The lymphatics of the lower limb, following the venous supply, consist of both deep and superficial systems. Only the superficial nodes are palpable. The superficial inguinal nodes include two groups ([Fig. 17-9](#)). The *horizontal group* lies in a chain high in the anterior thigh below the inguinal ligament. It drains the superficial portions of the lower abdomen and buttock, the external genitalia (but not the testes), the anal canal and perianal area, and the lower vagina. The *vertical group* clusters near the upper part of the saphenous vein and drains a corresponding region of the leg.

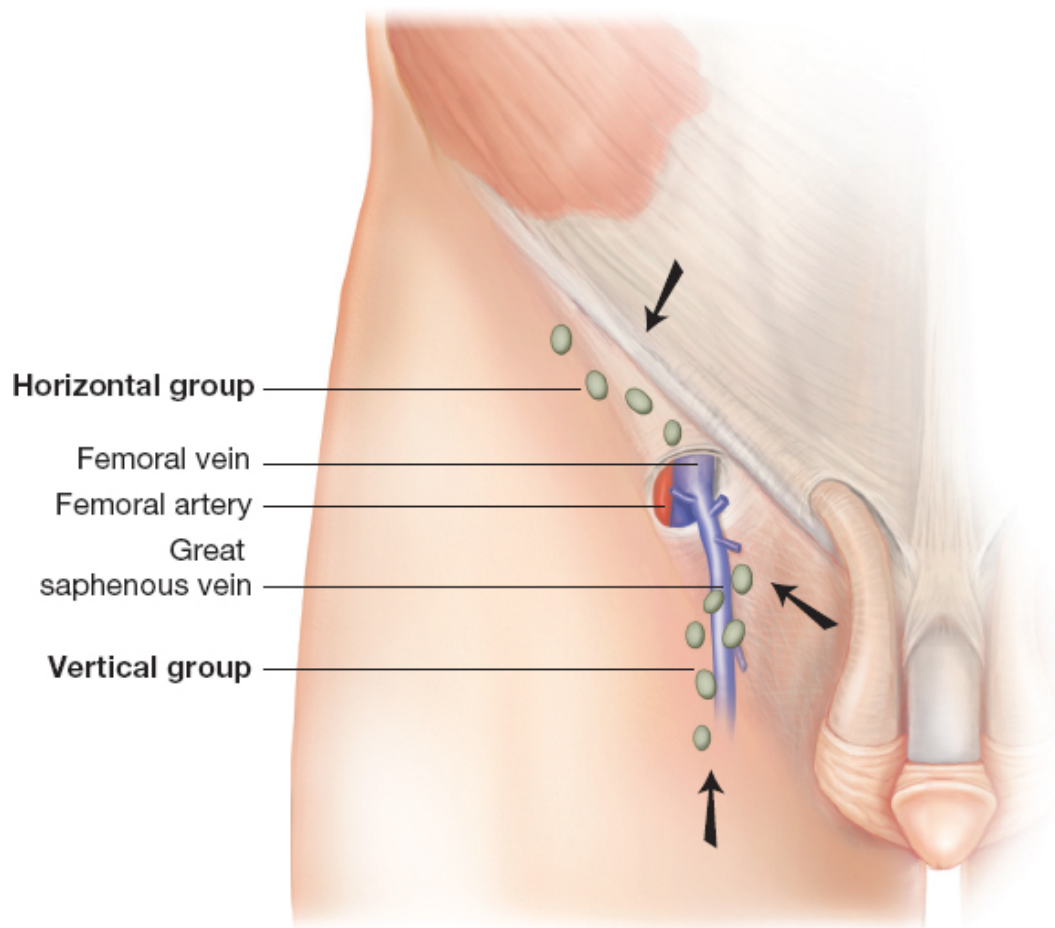

FIGURE 17-9. Superficial inguinal lymph nodes.

By contrast, lymphatics from the portion of leg drained by the small saphenous vein (the heel and outer aspect of the foot) join the deep system at the level of the popliteal space. Lesions in this space are not usually associated with palpable inguinal lymph nodes.

Transcapillary Fluid Exchange

Blood circulates from arteries to veins through the capillary bed ([Fig. 17-10](#)). Most filtered fluid returns to the circulation not as fluid resorbed at the venous end of the capillaries, but as lymph. The kidneys also play a role in retention of sodium and water when plasma volume goes down. Any aberration of (1) *venous capillary pressure*, (2) *capillary osmotic pressure*, or (3) *abnormal fluid balance*—either by exogenous administration or by resorption by the kidney—can cause *edema*, extracellular fluid that becomes

clinically apparent as swelling, especially of the lower extremities.⁵⁻⁷ Edema that is *compressible*, or lessens when external pressure is applied, is known as *pitting edema*. **Lymphedema**, from obstructed lymphatic drainage, is usually not compressible. *Lymphadenopathy* refers to enlarged lymph nodes, with or without tenderness. Distinguish between local and generalized lymphadenopathy by locating either a causative lesion in the drainage area or enlarged nodes in at least two other noncontiguous lymph node regions.

Mechanisms for the development of **edema** include increased plasma volume from sodium retention, altered capillary dynamics resulting in net filtration, inadequate removal of filtered lymph fluid, lymphatic or venous obstruction, and increased capillary permeability.^{8,9} See Table 17-1, Types of Peripheral Edema, p. 583.

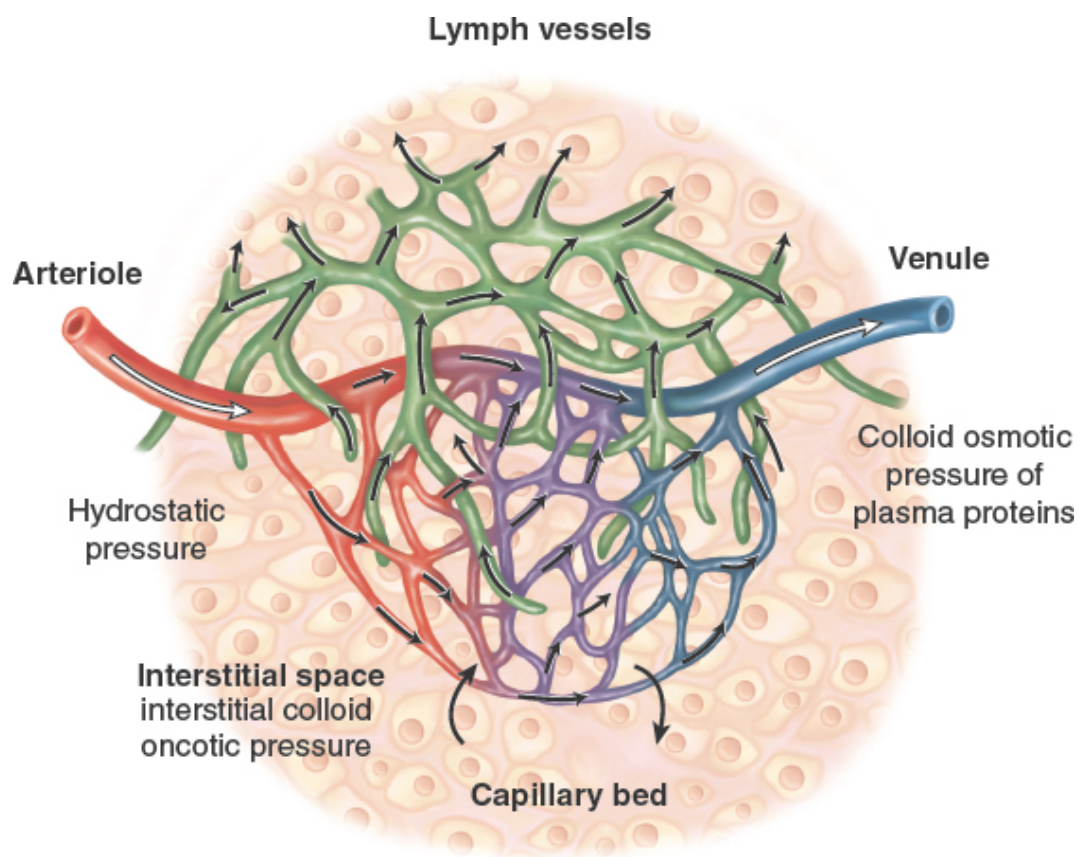

FIGURE 17-10. Capillary fluid exchange.

HEALTH HISTORY: GENERAL APPROACH

You should approach a person presenting with signs and symptoms relating to the peripheral vascular system with the goal of *determining the integrity of the system*, which, as previously described, consists of arteries, veins, and lymphatics. It will be important for you to ask directed questions to distinguish nonspecific complaints—such as pain or weakness—from neurologic or musculoskeletal etiologies in an attempt to narrow the differential diagnosis. Questions such as (1) how rapidly the symptoms began and (2) what activity the person was doing (if any) when the symptoms started, while still important, are less helpful in the peripheral vascular system. In an effort to distinguish these complaints, try to determine the *perfusion* of the extremity in question, as musculoskeletal and neurologic disorders should not alter the extremity's blood supply. Symptoms related to the peripheral vascular system are usually worsened when the oxygen consumption exceeds the supply such as during exertion. Specific questions for the extremities that can aid you in determining perfusion include asking about color; throbbing or pulsatile quality; temperature; hair loss (especially for chronic complaints); symptoms provoked by exertion; and any swelling, ulceration, or gangrene.

Common or Concerning Symptoms

- Pain and/or swelling of legs or arms
- Cramping in legs on exertion with relief with rest (intermittent claudication)
- Cold, numbness, pallor or discoloration in the legs; hair loss
- Abdominal, flank, or back pain

Peripheral Arterial Disease

Peripheral arterial disease (PAD) is generally defined as atherosclerotic disease distal to the aortic bifurcation, although some guidelines also include the abdominal aorta.^{10,11} Detection is doubly important because PAD is both a marker for cardiovascular morbidity and mortality and a harbinger of

functional decline. Risk of death from myocardial infarction (MI) and stroke triples in adults with PAD.

Pain or Swelling in Legs or Arms.

Presenting symptoms almost always involve pain, swelling, and/or discoloration in the area of arterial distribution. Pain in the extremities can also arise from the skin, musculoskeletal system, or nervous system. It may also be referred, like the pain of MI that radiates to the left arm.

See Table 17-2, Painful Peripheral Vascular Disorders and Their Mimics, pp. 584–587.

- Ask about any pain or cramping in the legs that occurs at rest and during exertion.
- Is the pain relieved by resting within 10 minutes (*intermittent claudication*)?
- Is there associated swelling in the legs or arms with the pain?

Symptomatic limb ischemia with exertion is usually atherosclerotic PAD. Pain with walking or prolonged standing, radiating from the spinal area into the buttocks, thighs, lower legs, or feet, is neurogenic claudication.

Only 10% of patients have the classic features of leg pain with exertion relieved by rest.¹² Another 30% to 50% have atypical leg pain, and up to 60% are asymptomatic. Asymptomatic patients can have significant functional impairment that limits or slows walking to avoid symptoms as PAD is progressing.

Because most patients with PAD report minimal symptoms, inquire about two common types of atypical leg pain from PAD that occur prior to critical limb ischemia: *leg pain on exertion and rest* (exertional pain that can begin at rest), and *exertional leg pain/carry on* (exertional pain that does not stop the patient from walking). Ask specifically about the PAD warning signs that follow, particularly in patients age ≥ 50 years and those with PAD risk factors, especially smoking, but also diabetes, hypertension, elevated cholesterol, African American ethnicity, and coronary artery disease (CAD). Note that these risk factors are the same as the risk factors for CAD.

Atherosclerosis is a systemic arterial illness. When the symptoms or risk factors described in [Box 17-2](#) are present, pursue careful examination and testing with the ankle–brachial index (ABI) (see also p. 578).

Box 17-2. Peripheral Arterial Disease Warning Signs

- Fatigue, aching, numbness, or pain that limits walking or exertion in the legs; if present, identify the location
- Erectile dysfunction
- Any poorly healing or nonhealing wounds of the legs or feet
- Any pain present when at rest in the lower leg or foot and changes when standing or supine
- Abdominal pain after meals and associated food fear and weight loss (see [Chapter 19](#), Abdomen, p. 618)
- Any first-degree relatives with an abdominal aortic aneurysm

Symptom location suggests the site of arterial ischemia based on the artery's perfusion:

- Buttock, hip: aortoiliac
- Genitalia presenting as erectile dysfunction: aortoiliac–pudendal
- Thigh: common femoral or aortoiliac
- Upper calf: superficial femoral
- Lower calf: popliteal
- Foot: tibial or peroneal

Cold, Numbness, Pallor or Discoloration in the Legs/Hair Loss

- Ask also about coldness, numbness, discoloration or pallor in the legs or feet.
- Ask about loss of hair over the anterior tibial surfaces.

Hair loss over the anterior tibiae points to decreased arterial perfusion. “Dry” or brown-black ulcers from **gangrene** may ensue.

Abdominal, Flank, or Back Pain.

Clarifying abdominal complaints related to the vasculature is difficult; however, they still relate to the perfusion of the organ systems. The acute onset of symptoms in the abdomen should raise the concern of arterial

thrombosis. Symptoms here can also be related to oxygen supply–demand mismatch. For example, if the symptoms are provoked when the patient is eating (and thus, the abdominal viscera need a greater oxygen supply), the symptoms likely result from arterial pathology. This can evoke fear of eating (**food fear**) or progress to anorexia.

An expanding hematoma from an abdominal aortic aneurysm (AAA) may cause symptoms by compressing the bowel, aortic branch arteries, or the ureters.^{13,14} Prevalence of AAAs in first-degree relatives is 15% to 28%.¹⁵

These symptoms suggest mesenteric ischemia from arterial embolism, arterial or venous thrombosis, bowel volvulus or strangulation, or hypoperfusion. Failure to detect acute symptoms can result in bowel necrosis and even death.

If the pain is relieved by sitting and bending forward, or if there is bilateral buttock or leg pain, the etiology is more likely to be spinal stenosis.¹⁶

- Ask about abdominal, flank, or back pain, especially in older smokers. Is there unusual constipation or distention? Inquire about urinary retention, difficulty voiding, erectile dysfunction, and renal colic.
- If there is persistent abdominal pain, ask about any *food fear* (patients do not want to eat because they experience the pain), weight loss, or dark stool.

Food fear and weight loss suggest chronic intestinal ischemia of the celiac or superior or inferior mesenteric arteries.

Peripheral Venous Disease (or Venous Thromboembolism)

Thromboembolic disorders of the peripheral venous system in the lower extremities are also common; as many as 2,000,000 people per year are diagnosed with a deep venous thrombosis (DVT) in the United States, and up to 20% of those have a pulmonary embolism (PE).^{17,18} In addition, DVT in the upper extremity now represents about 10% of the cases of DVT, reflecting complications from increased placement of central venous

catheters, cardiac pacemakers, and defibrillators.¹⁹ Most patients present with unilateral or asymmetric swelling of the extremities.

See Table 17-2, Painful Peripheral Vascular Disorders and Their Mimics, pp. 584–587.

These symptoms point to upper extremity DVT, most commonly from catheter-associated thrombosis.¹⁹ Most patients are asymptomatic with thrombosis detected on routine screening.

Because individual clinical features have poor diagnostic value, experts recommend use of well-validated formal clinical scoring systems like the Wells Clinical Score and the Geneva Score for all patients with suspected DVT.^{18,20,21}

- *In patients with central venous catheters*, ask about arm discomfort, pain, paresthesias, and weakness.
- Ask about pain or swelling in the calf or leg.

PHYSICAL EXAMINATION: GENERAL APPROACH

As with the clinical interview, we aim to examine the integrity of the arterial, venous, and lymphatic systems of the extremities and abdomen. We do this by ensuring pulses are equal throughout the extremities and that the perfusion of the extremities is intact. It is wise to progress through the examination in a top-down fashion, examining the carotid arteries, then upper extremities, followed by the abdomen, followed by the lower extremities. In doing so, compare and contrast the (1) quality of pulses, (2) size of the arteries, (3) temperature of the extremities, (4) hair patterns of the extremities, and (5) presence or absence of edema from *side to side*. When examining the abdomen, always consider palpating the abdominal aorta. If you discover a pulsatile mass, you may have uncovered an AAA, a potentially life-threatening disease. As you intensify your focus on the peripheral vascular system, recall that PAD is often asymptomatic and underdiagnosed, leading to significant morbidity and mortality.

TECHNIQUES OF EXAMINATION

Key Components of the Peripheral Vascular System Examination

Arms:

- Inspect the upper extremities (size, symmetry, swelling, venous pattern, color).
- Palpate the upper extremities (radial pulse, brachial pulse, epitrochlear lymph nodes).

Abdomen:

- Palpate the inguinal lymph nodes (size, consistency, discreteness, any tenderness).
- Inspect and palpate the abdomen (aortic width and pulsation).
- Auscultate the abdomen (aortic, renal, and femoral bruits).

Legs:

- Inspect the lower extremities (size, symmetry, swelling, venous pattern, skin color, temperature, ulcers, hair loss).
- Palpate the lower extremities (femoral pulse, popliteal pulse, dorsalis pedis pulse, posterior tibial pulse, temperature, swelling, edema).

In addition, review the techniques for assessing blood pressure, the carotid artery, the aorta, and the renal and femoral arteries on the pages indicated below.

- Measure the blood pressure in both arms (see [Chapter 8](#), General Survey, Vital Signs, and Pain, p. 579).
- Palpate the carotid upstroke, auscultate for bruits (see [Chapter 16](#), Cardiovascular System, p. 511).
- Palpate the aorta and assess its maximal diameter (see [Chapter 19](#), Abdomen, p. 645).

Arms

Inspection.

Inspect both arms from the fingertips to the shoulders. Note:

- Size, symmetry, and any swelling
- Venous pattern
- Color of the skin and nail beds and the texture of the skin

Swelling from lymphedema of the arm and hand may follow axillary node dissection and radiation therapy.

Visible venous collaterals, swelling, edema, and discoloration signal upper extremity DVT.¹⁹

Palpation.

Palpate for the *radial pulses*, *brachial pulses*, and one or more of the *epitrochlear lymph nodes*.

There are several recommended systems for grading the amplitude of arterial pulses. One system proposed in the 2016 American College of Cardiology (ACC)/American Heart Association (AHA) guidelines uses a scale of 0 to 3, as shown in [Box 17-3](#).¹⁵

If an artery is widely dilated, it is aneurysmal.

Box 17-3. Recommended Grading of Pulses

3+	Bounding
2+	Brisk, expected (normal)
1+	Diminished, weaker than expected
0	Absent, unable to palpate

Bounding carotid, radial, and femoral pulses are present in aortic regurgitation.

Pulsus parvus refers to weak pulses, usually seen with atherosclerotic PVD, while **pulsus tardus** refers to sluggish

pulses, usually occurring in the setting of aortic stenosis or low cardiac output.

Palpate the radial pulse with the pads of your fingers on the flexor surface of the lateral wrist (Fig. 17-11). Partially flexing the patient's wrist may help you feel this pulse. Compare the pulses in both arms.

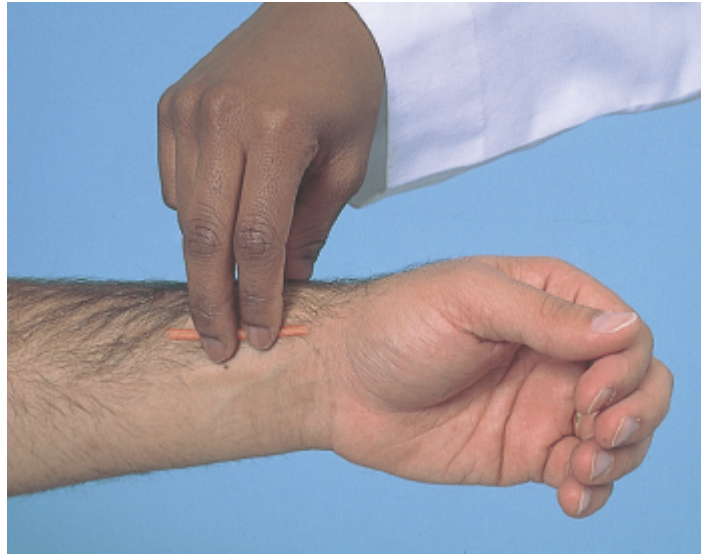

FIGURE 17-11. Palpating the radial pulse.



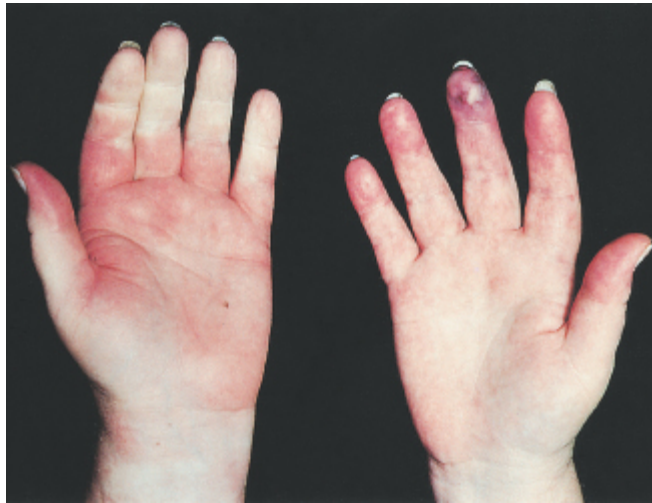

FIGURE 17-12. Raynaud disease.

In Raynaud disease, wrist pulses are typically normal, but spasm of more distal arteries causes episodes of sharply demarcated

pallor of the fingers, as shown in [Figure 17-12](#).

Capillary refill time in the digits of >5 seconds has low sensitivity and specificity and is not considered diagnostically helpful.²⁰

Palpate the brachial pulses. Flex the patient's elbow slightly and palpate the artery just medial to the biceps tendon at the antecubital crease ([Fig. 17-13](#)). The brachial pulse can also be palpated higher in the arm in the groove between the biceps and triceps muscles.



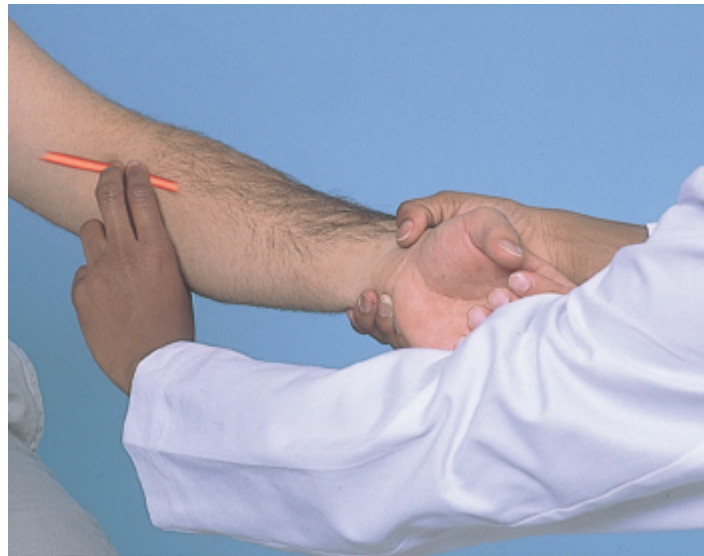

FIGURE 17-13. Palpating the brachial pulse.

Palpate one or more epitrochlear nodes. With the patient's elbow flexed to about 90° and the forearm supported by your hand, reach around behind the arm and feel in the groove between the biceps and triceps muscles, about 3 cm above the medial epicondyle ([Fig. 17-14](#)). If a node is present, note its size, consistency, and tenderness. Epitrochlear nodes are usually not palpable in healthy individuals.

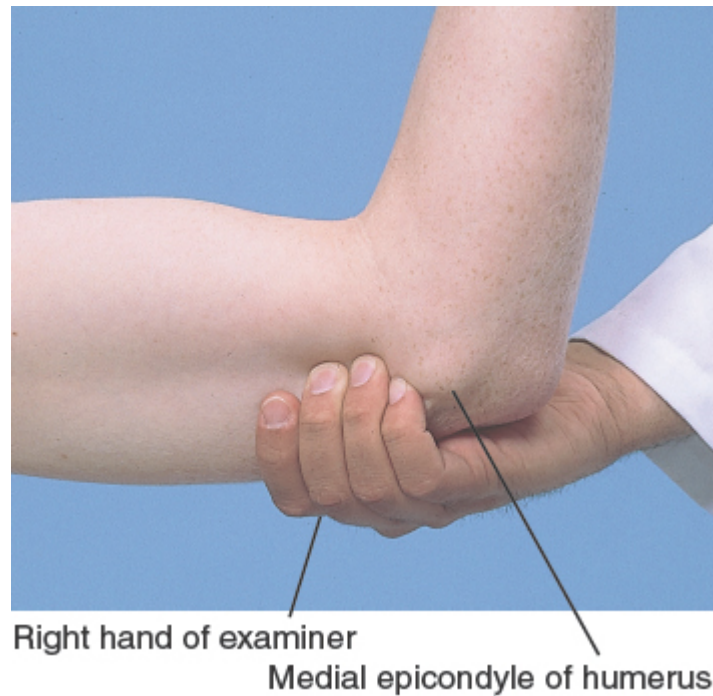

FIGURE 17-14. Palpating the epitrochlear nodes.

An enlarged epitrochlear node suggests local or distal infection or may be associated with **lymphadenopathy** from lymphoma or human immunodeficiency virus (HIV).

Abdomen

For techniques of examination of the abdominal aorta, see [Chapter 19, Abdomen](#), pp. 634–638. In brief, listen for aortic, renal, and femoral bruits. Palpate and estimate the width of the abdominal aorta in the epigastric area by measuring the aortic width between two fingers, especially in older adults and smokers due to higher risk of AAA. Assess for a pulsatile mass.

Note that an inguinal mass suspicious for an incarcerated hernia is often diagnosed as an AAA at surgery.¹³

Palpation.

Palpate the superficial inguinal nodes, including both the horizontal and the vertical groups ([Fig. 17-15](#)). Note their size, consistency, and discreteness, and note any tenderness. Nontender, discrete inguinal nodes up to 1 cm or even 2 cm in diameter are commonly palpable in healthy people.

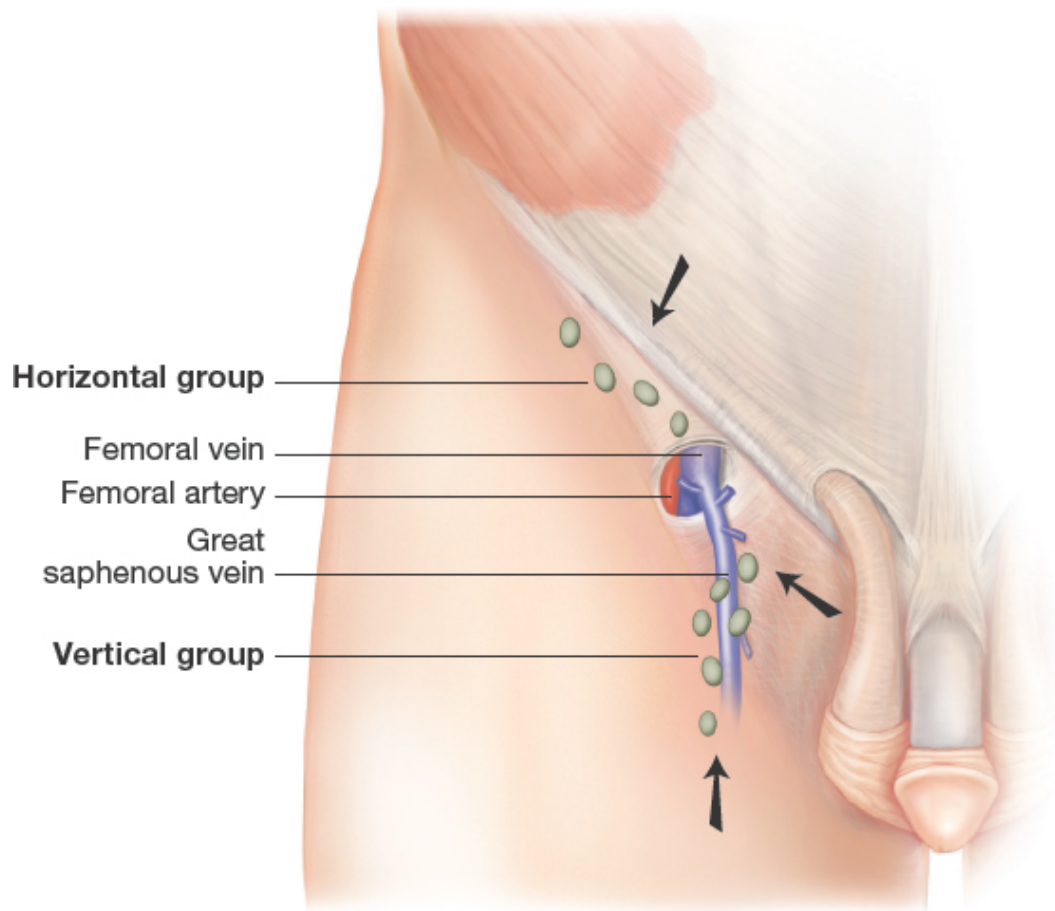

FIGURE 17-15. Superficial inguinal lymph nodes.

Legs

The patient should be supine and draped so that the external genitalia are covered and the legs fully exposed. Stockings, leggings, or socks should be removed.

Inspection.

Inspect both legs from the groin and buttocks to the feet. Note:

- Their *size and symmetry*—Inspect and compare the thighs, calves, and ankles for symmetry. Note their relative size. It is wise to use a tape ruler to measure the circumference of the thighs, calves, and ankles. Normally, the difference in calf circumference is <3 cm. Measure and compare other areas of asymmetry, if needed, including the thighs and ankles.
- Any *swelling or edema*—Unilateral or bilateral? Extent of swelling?

- *Venous pattern and any venous enlargement*—Inspect the saphenous system for *varicosities*. If present, ask the patient to stand, which allows any varicosities to fill with blood and makes them visible; these changes are easily missed when the patient is supine (Fig. 17-16). Palpate along any varicosities to check for thrombophlebitis.
- *Any pigmentation, rashes, scars, or ulcers*
- Color and texture of the skin
- Color of the nail beds
- Distribution of hair on the lower legs, feet, and toes

Calf asymmetry >3 cm increases the LR for DVT to >2.²⁰ Also consider muscle tear or trauma, Baker cyst (posterior knee), and muscular atrophy.

Local swelling, redness, warmth, and a subcutaneous cord signal superficial thrombophlebitis, an emerging risk factor for DVT.²² Asymmetric warmth and redness over the calf signal cellulitis.

Unilateral calf and ankle swelling, and edema suggest venous thromboembolism (VTE) from DVT, chronic venous insufficiency from prior DVT, or incompetent venous valves; or it may be lymphedema. If you detect unilateral swelling or edema, *measure the calves* 10 cm below the tibial tuberosity. Bilateral edema is present in heart failure, cirrhosis, and nephrotic syndrome. Venous distention suggests a venous cause of edema.



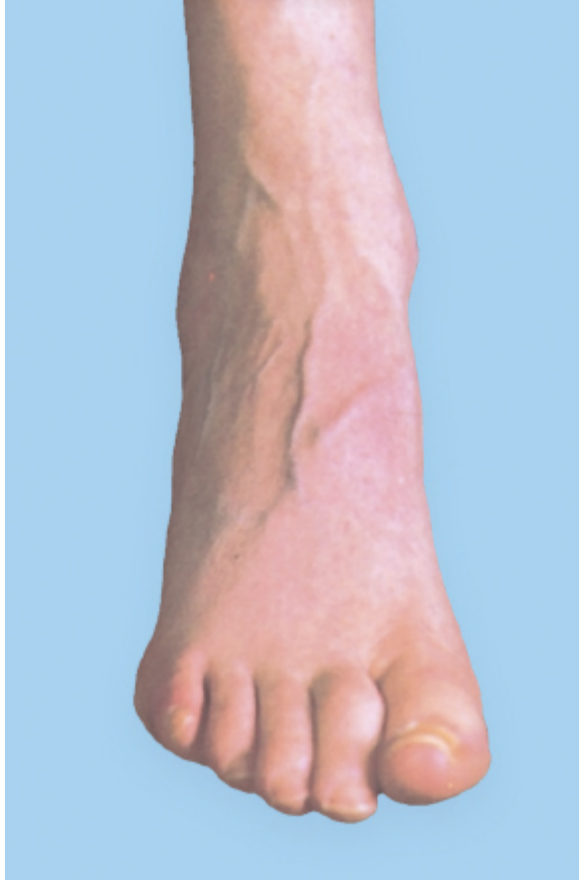

FIGURE 17-16. Note the prominent veins.



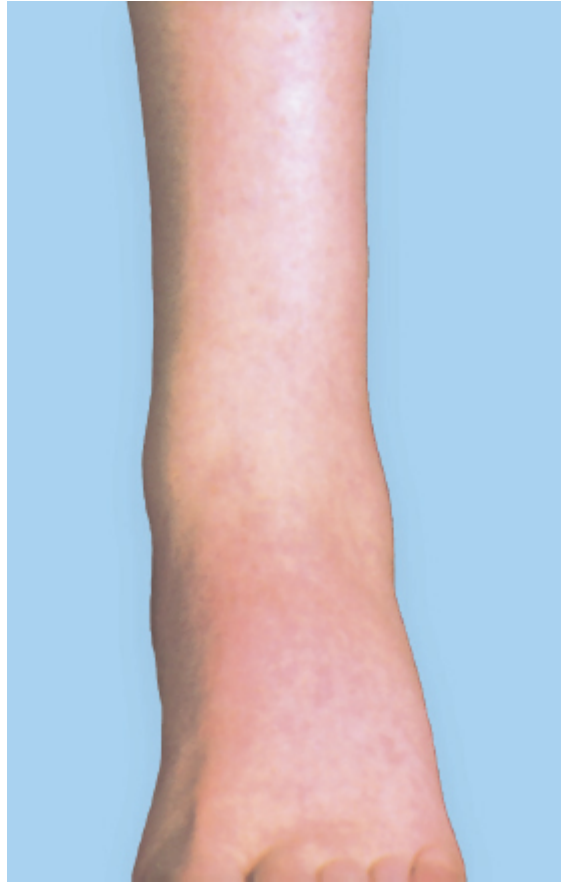

FIGURE 17-17. Pretibial edema.

Edema may obscure the veins, tendons, and bony prominences (Fig. 17-17).

Varicose veins are dilated and tortuous. Their walls may feel somewhat thickened (Fig. 17-18). See also Table 17-3, Chronic Insufficiency of Arteries and Veins, p. 588.



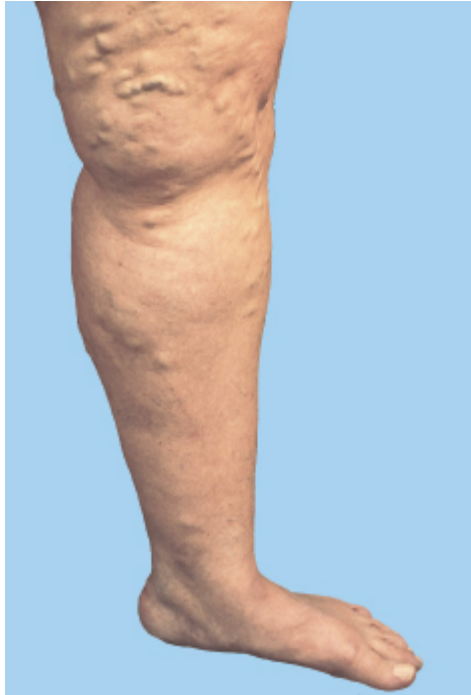

FIGURE 17-18. Varicose veins.

Ulcers or sores on the feet raise the likelihood ratio (LR) of peripheral vascular disease to 7.²⁰ See [Table 17-4](#), Common Ulcers of the Ankles and Feet, p. 589.

Brownish discoloration or ulcers just above the malleolus suggest *chronic venous insufficiency*.

Thickened, brawny skin suggests lymphedema and advanced venous insufficiency.

Atrophic and hairless skin is commonly present in PAD but not diagnostic.

Palpation: Peripheral Arterial Pulses.

Palpate the femoral, popliteal, and pedal pulses to assess the arterial circulation.

- *Femoral pulse.* Press deeply, below the inguinal ligament and about midway between the anterior superior iliac spine and the symphysis pubis ([Fig. 17-19](#)). As in deep abdominal palpation, the use of two hands, one

on top of the other, may be helpful, especially in patients who are obese, in whom it can be particularly difficult to palpate the femoral pulse.

- *Popliteal pulse.* The patient's knee should be somewhat flexed, with the leg relaxed. Place the fingertips of both hands so that they just meet in the midline behind the knee and press them deeply into the popliteal fossa (Fig. 17-20). The popliteal pulse is more difficult to find than other pulses. It is deeper and feels more diffuse.



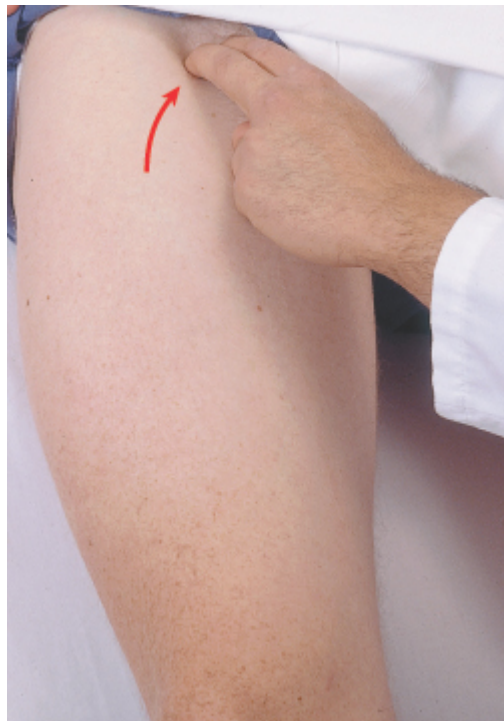

FIGURE 17-19. Palpating the right femoral pulse.

If the femoral pulse is absent, the LR of PAD is >6 .²⁰ If the occlusion is at the aortic or iliac level, all pulses distal to the occlusion are typically affected and may cause postural color changes (see p. 575).

An exaggerated, widened femoral pulse suggests the pathologic dilatation of a *femoral aneurysm*.

An exaggerated, widened popliteal pulse suggests a popliteal artery aneurysm. Popliteal and femoral aneurysms are

uncommon. They are usually from atherosclerosis and occur primarily in men age ≥ 50 years.



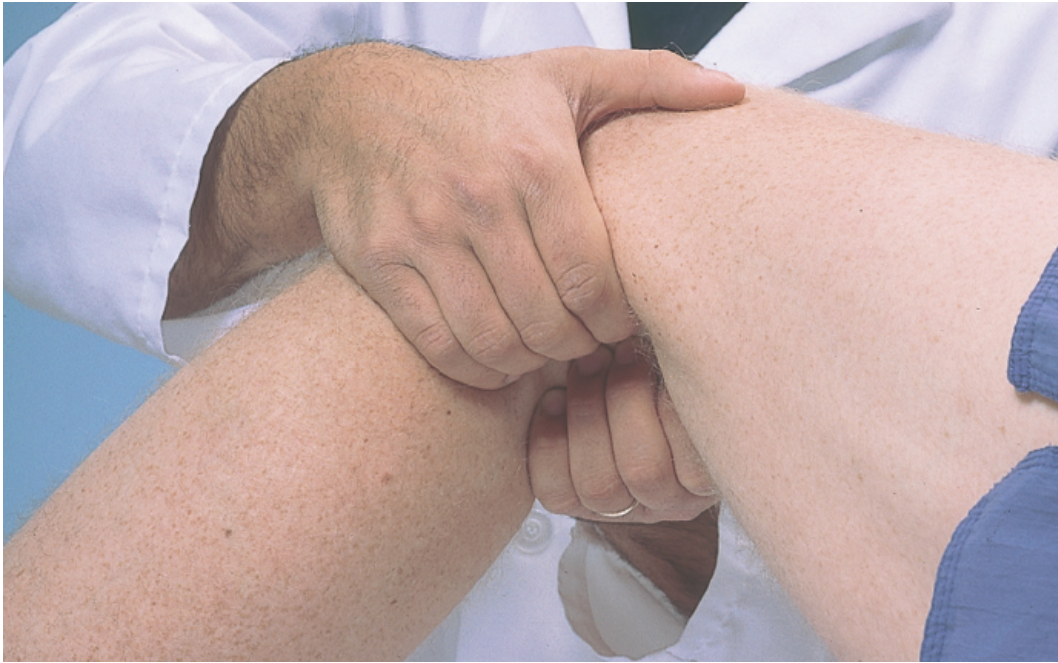

FIGURE 17-20. Palpating the popliteal pulse.

If you cannot palpate the popliteal pulse with this approach, try with the patient prone. Flex the patient's knee to about 90° , let the lower leg relax against your shoulder or upper arm, and press your two thumbs deeply into the popliteal fossa ([Fig. 17-21](#)).



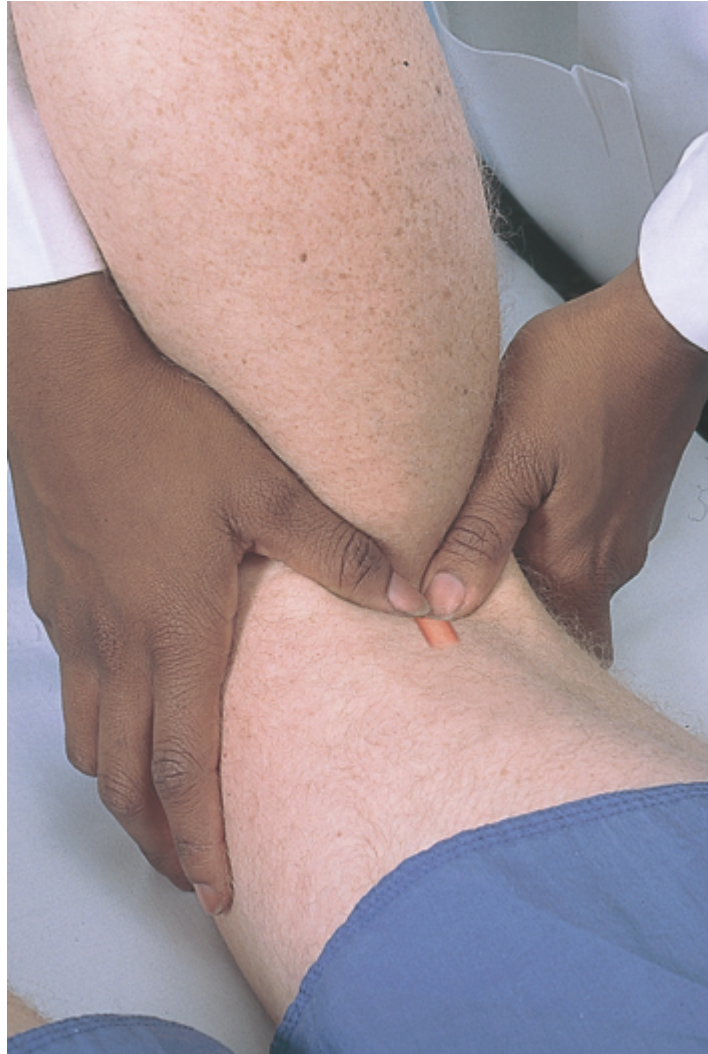

FIGURE 17-21. Deeply palpating the popliteal fossa, prone position.

- *Dorsalis pedis pulse.* Palpate the dorsum of the foot (not the ankle) just lateral to the extensor tendon of the great toe ([Fig. 17-22](#)). The DP artery may be congenitally absent or branch higher in the ankle. If you cannot feel a pulse, explore the dorsum of the foot more laterally.
- *Posterior tibial pulse.* Curve your fingers behind and slightly below the medial malleolus of the ankle ([Fig. 17-23](#)). This pulse may be hard to feel in a swollen or a thick ankle due to surrounding fat ([Box 17-4](#)).



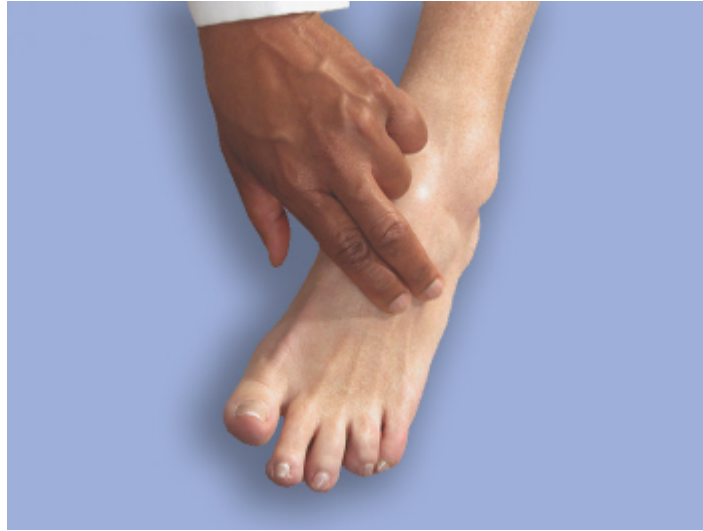

FIGURE 17-22. Palpating the dorsalis pedis pulse.

Absent pedal pulses with normal femoral and popliteal pulses raise the LR of PAD to >14 .²⁰



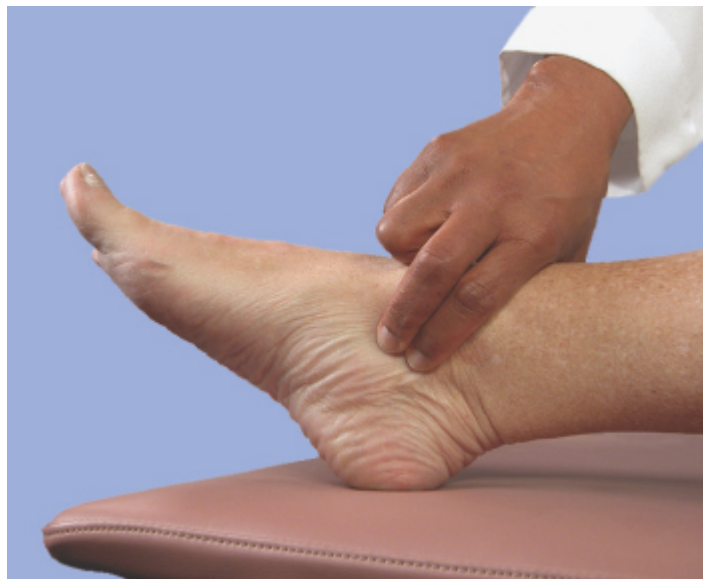

FIGURE 17-23. Palpating the posterior tibial pulse.

Acute arterial occlusion from embolism or thrombosis causes pain and numbness or tingling. The limb distal to the occlusion becomes cold, pale, and pulseless. Pursue emergency treatment.

Box 17-4. Tips for Palpating Difficult Pulses

1. Position your body and examining hand comfortably; awkward positions decrease tactile sensitivity.
2. Once your hand is positioned properly, linger and vary the pressure of your fingers to pick up a weak pulsation. If unsuccessful, explore the area gently but more deliberately.
3. Think of the position and depth of the pulse. A pulse may require several fingers or may require two hands to properly palpate.
4. Do not mistake the patient's pulse with your own pulsating fingertips. If needed, count your own heart rate and compare it to the patient's. The rates are usually different. Your carotid pulse is convenient for this comparison.
5. In some cases, it is helpful to compare the pulse you are trying to palpate with the patient's carotid or radial pulse simultaneously.

Assess the temperature of the feet and legs with the backs of your fingers. Compare one side with the other.

Asymmetric coolness of the feet has a positive LR of >6 for PAD.²⁰

Poikilothermia is the relative hypothermia of one extremity as compared with another. It is usually seen in peripheral vascular disease.

Palpation: Peripheral Veins.

If swelling or edema is present, *palpate for pitting edema*. Press firmly but gently with your thumb for at least 2 seconds (1) over the dorsum of each foot, (2) behind each medial malleolus, and (3) over the shins (Fig. 17-24). Look for *pitting*—a depression caused by pressure from your thumb. Normally there is none. The severity of edema is graded on a subjective four-point scale, from slight to very marked. See Table 17-1, Types of Peripheral Edema, p. 583.



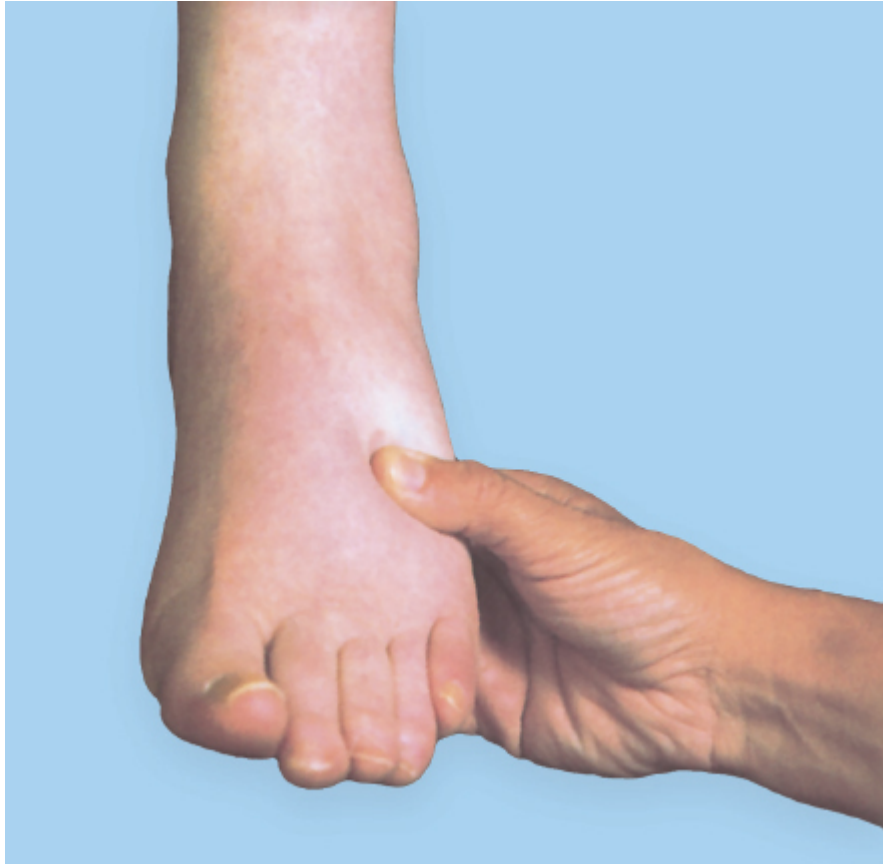

FIGURE 17-24. Palpating for pitting edema.

Palpate for any venous tenderness or cords, which can accompany a DVT.

- Palpate the inguinal area just medial to the femoral pulse for tenderness of the femoral vein.
- Next, with the patient's leg flexed at the knee and relaxed, palpate the calf. With your fingerpads, gently compress the calf muscles against the tibia and search for any tenderness or cords.



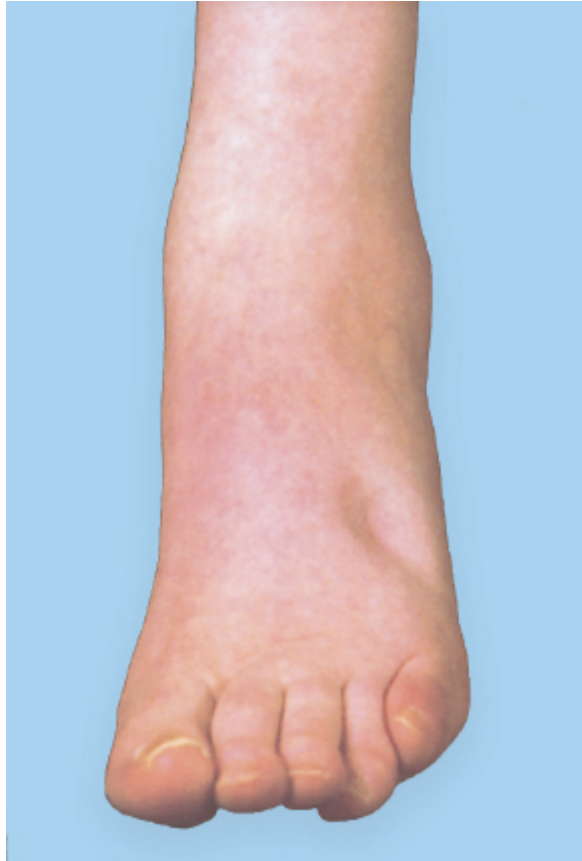

FIGURE 17-25. 3+ pitting edema.

Pitting edema scale:

1+: Barely detectable impression when finger is pressed into skin

2+: Slight indentation; 15 seconds to rebound

3+: Deeper indentation; 30 seconds to rebound

4+: >30 seconds to rebound

Figure 17-25 shows 3+ pitting edema.

A painful, pale, swollen leg, together with tenderness in the groin over the femoral vein, suggests deep *iliofemoral thrombosis*. Risk of PE in proximal vein thrombosis is 50%.²³

Only half of patients with DVT in the calf have tenderness or venous cords, and absence of calf tenderness does not rule out thrombosis. Note that the *Homan sign*, discomfort behind the

knee with forced dorsiflexion on the foot, is neither sensitive nor specific, and discredited by Homan himself.²⁰

SPECIAL TECHNIQUES

Assessing for Peripheral Arterial Disease

Ankle–Brachial Index.

If the patient presents with history and examination findings suspicious of peripheral vascular disease, such as pain, claudication, numbness, weakness, weak to absent dorsalis pedis and posterior tibial pulses, or pallor of distal extremities, then measuring the *ankle–brachial index (ABI)* is an important diagnostic technique. The ABI is the ratio of blood pressure measurements in the foot and arm. This noninvasive method is simple, reproducible, and accurate at detecting the decreased blood pressure distal to an arterial stenosis.²⁴ It is often used to assess PAD.

Measuring Brachial Pressure. The patient should be resting in the supine position for 10 minutes. Place a blood pressure cuff on the arm (Fig. 17-26), then apply ultrasound gel over the brachial pulse. Using the transducer of a handheld vascular Doppler, locate the brachial pulse. Inflate the cuff to 20 mm Hg above the last audible pulse. Deflate the cuff slowly (approximately 1 mm Hg/sec) and record the pressure at which the pulse becomes audible again. Obtain two measures in each arm and record the average as the brachial pressure in that arm.

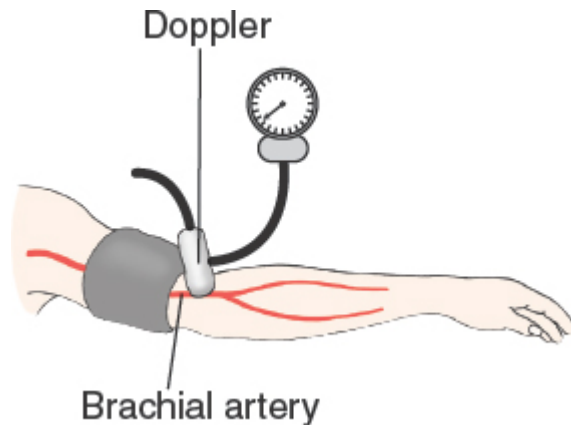

FIGURE 17-26. Measuring the brachial pressure.

Measuring Ankle Pressures. Now place the blood pressure cuff on the ankle proximal to the malleoli (Fig. 17-27), then apply ultrasound gel over the dorsalis pedis artery. Using the transducer of a handheld vascular Doppler, locate the DP pulse. Inflate the cuff to 20 mm Hg above the last audible pulse. Deflate the cuff slowly (approximately 1 mm Hg/sec) and record the pressure at which the DP pulse becomes audible again. Repeat the previous steps for the posterior tibial artery. Then repeat both measurements (DP and PT) on the opposite leg.

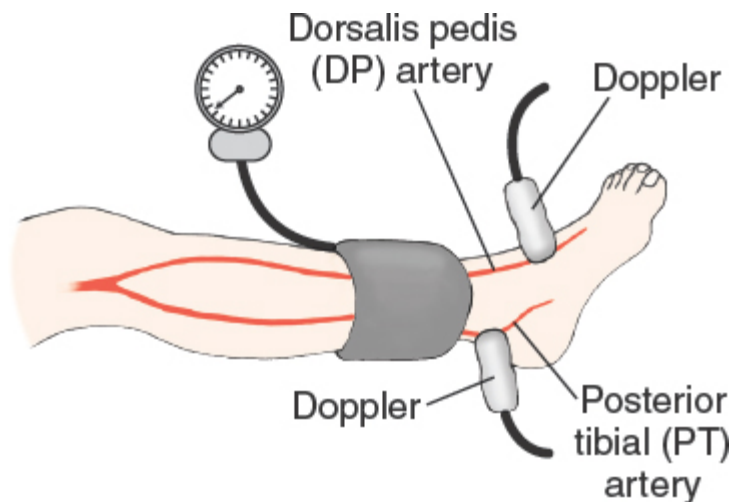

FIGURE 17-27. Measuring the ankle pressure.

In elderly patients or those with diabetes, the limb vessels may be fibrotic or calcified. In this case, the vessel may be resistant to collapse by the blood pressure cuff, and a signal may be

heard at high cuff pressures. The persistence of a signal at a high pressure in these individuals results in an artifactually elevated blood pressure value.²⁵

Calculating the ABI. An ABI is calculated for each leg. The ABI value is determined by taking the higher pressure of the two arteries at the ankle, divided by the brachial arterial systolic pressure. Calculated ABI values should be recorded to two decimal places.²⁵

$$\text{Right ABI} = \frac{\text{Highest Pressure in Right Foot}}{\text{Highest Pressure in Both Arms}}$$

$$\text{Left ABI} = \frac{\text{Highest Pressure in Left Foot}}{\text{Highest Pressure in Both Arms}}$$

Interpreting the ABI. Normal ABI ranges from 0.90 to 1.40 because the pressure is normally higher in the ankle than the arm.

Values >1.40 suggest a noncompressible calcified vessel. A value <0.90 is considered diagnostic of PAD; values <0.5 suggest severe PAD.

Evaluating Arterial Perfusion of the Hand

If you suspect arterial insufficiency in the arm or hand, try to palpate the *ulnar pulse* as well as the radial and brachial pulses. Press deeply on the flexor surface of the medial wrist (Fig. 17-28). Partially flexing the patient's wrist may help you. The pulse of a normal ulnar artery may not be palpable.



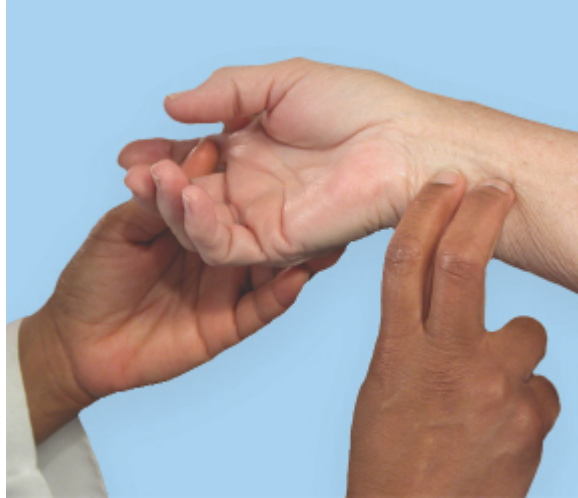

FIGURE 17-28. Palpating the ulnar pulse.

Arterial occlusive disease is much less common in the arms than in the legs. Absent or diminished pulses at the wrist occur in acute embolic occlusion and in *Buerger disease*, or *thromboangiitis obliterans*.

Allen Test.

The **Allen test** compares patency of the ulnar and radial arteries. It also ensures patency of the ulnar artery before puncturing the radial artery for blood samples. The patient should rest with hands in lap, palms up.

Ask the patient to make a tight fist with one hand; then compress both radial and ulnar arteries firmly between your thumbs and fingers ([Fig. 17-29](#)).



FIGURE 17-29. Compressing both the radial and ulnar arteries.

Next, ask the patient to open the hand into a relaxed, slightly flexed position ([Fig. 17-30](#)). The palm is pale.

Release your pressure over the ulnar artery. If the ulnar artery is patent, the palm flushes within about 3 to 5 seconds ([Fig. 17-31](#)).



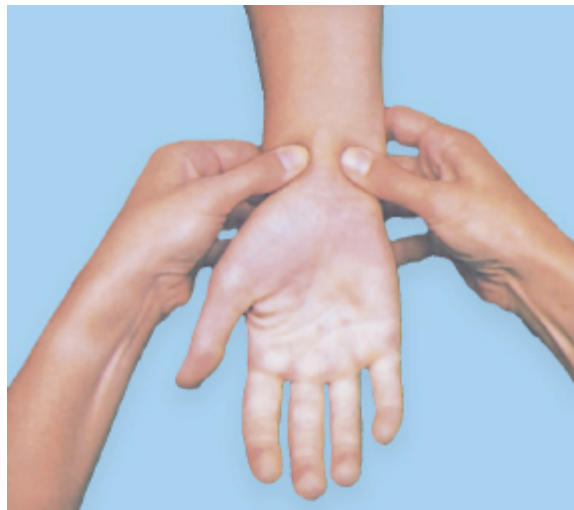

FIGURE 17-30. Pallor when hand relaxed.



FIGURE 17-31. Palmar flushing—Allen test showing patent arterial circulation.

Extending the hand fully may cause **pallor** and a falsely positive test.

Test patency of the radial artery by releasing the radial artery while still compressing the ulnar artery.

RECORDING YOUR FINDINGS

Note that initially you may use sentences to describe your findings; later you will use phrases. Written descriptions of lymph nodes appear in [Chapter 11](#), Head and Neck (see p. 343). Likewise, assessment of the carotid pulse is recorded in [Chapter 16](#), Cardiovascular System (see pp. 510–512).



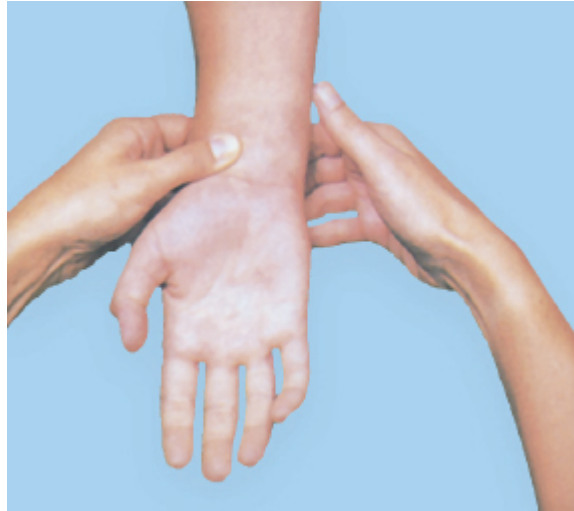

FIGURE 17-32. Palmar pallor—Allen test showing possible occlusive disease.

Persisting pallor indicates occlusion of the ulnar artery or its distal branches, as shown in Figure 17-32.

The Barbeau test is more objective than the Allen test. It is performed in a similar manner and uses a pulse oximeter to determine arterial patency.²⁶

Recording the Peripheral Vascular System Examination

“Extremities are warm and without edema. No varicosities or stasis changes. Calves are supple and nontender. No femoral or abdominal bruits. Brachial, radial, femoral, popliteal, dorsalis pedis (DP), and posterior tibial (PT) pulses are 2+ and symmetric.”

OR

“Extremities are pale below the midcalf, with notable hair loss. Rubor noted when legs dependent but no edema or ulceration. Bilateral femoral bruits; no abdominal bruits heard. Brachial and radial pulses 2+; femoral, popliteal, DP, and PT pulses 1+.”

(It is more helpful and less time consuming to record pulses in a table format):

	Radial	Brachial	Femoral	Popliteal	Dorsalis Pedis	Posterior Tibial
RT	2+	2+	1+	1+	1+	1+
LT	2+	2+	1+	1+	1+	1+

These findings suggest atherosclerotic peripheral arterial disease.

HEALTH PROMOTION AND COUNSELING: EVIDENCE AND RECOMMENDATIONS

Important Topics for Health Promotion and Counseling

- Screening for lower extremity peripheral artery disease
- Screening for abdominal aortic aneurysm

Screening for Lower Extremity Peripheral Artery Disease

Epidemiology.

An estimated 200 million people globally have atherosclerotic lower extremity peripheral artery disease (PAD), although only a minority have classic claudication (exertional calf pain).²⁷ Prevalence increases with age, rising from 8% of adults age 65 to 75 years to 18% of adults 75 years of age and older.²⁸ Prevalence is higher in low-income and middle-income countries than in high-income countries. Risk factors for PAD include age ≥ 65 years, risk factors for atherosclerosis (diabetes, tobacco use, hyperlipidemia, hypertension), and known atherosclerotic disease in another vascular area (coronary, carotid, subclavian, renal, or mesenteric artery or abdominal aortic aneurysm).²⁹

Screening.

As mentioned, detecting PAD is important because it is both a marker for cardiovascular morbidity and mortality and a harbinger of functional decline. Risk of death from myocardial infarction and stroke triples in adults with PAD. PAD can be detected noninvasively using the ankle–brachial index (ABI) (see p. 578). The ABI is the ratio of blood pressure measurements in the foot and arm. Values less than 0.90 are considered abnormal. The ABI is reliable, reproducible, and easy to perform in the office. Although the sensitivity of an abnormal ABI is low (15% to 20%), the specificity is 99%, and the test has high positive and negative predictive values (both >80%).³⁰ The U.S. Preventive Services Task Force (USPSTF) does not advocate PAD screening because it found the available evidence insufficient to estimate the relative benefits and harms of ABI testing (I statement).³¹ However, the AHA/ACC practice guideline suggests that it is reasonable to use ABI to screen for PAD in patients with risk factors.^{32,33}

Screening for Abdominal Aortic Aneurysm

Epidemiology.

AAA is defined as an infrarenal aortic diameter ≥ 3 cm. The population prevalence of AAA in adults over age 50 years ranges from 3.9% to 7.2% in men and from 1.0% to 1.3% in women.³⁴ The dreaded consequence of AAA is rupture, which is often fatal—most patients die before reaching a hospital. The chances of rupture and mortality increase dramatically when the aortic diameter exceeds 5.5 cm. The strongest risk factors for AAA are older age, male sex, smoking, and family history; potential risk factors include history of other vascular aneurysms, taller height, CAD, cerebrovascular disease, atherosclerosis, hypertension, and hyperlipidemia.

Screening.

AAAs are detectable with abdominal ultrasound, which is a noninvasive, inexpensive, and accurate (sensitivity 94% to 100%; specificity 98% to 100%) screening test. Palpation is not sensitive enough to be recommended for screening. Because symptoms are uncommon, and screening can reduce AAA-related mortality by about 50% over 13 to 15 years, the USPSTF makes a grade B recommendation for one-time abdominal ultrasound screening of men ages 65 to 75 years who have smoked more than 100

cigarettes in a lifetime.³⁵ Clinicians can selectively offer screening to men in this age range who have never smoked (grade C); evidence is insufficient regarding screening women in this age range who have ever smoked (I statement). However, the USPSTF recommends against screening women who have never smoked (grade D).

Table 17-1. Types of Peripheral Edema

Approximately one third of total body water is extracellular fluid, which, in turn, is roughly 25% plasma; the remainder is interstitial fluid. Net plasma filtration appears to occur throughout the length of the capillary. Interstitial oncotic pressure is notably lower than plasma oncotic pressure, and lymphatic drainage plays a greater role in returning interstitial fluid to the circulation. Several clinical conditions disrupt these forces, resulting in *edema*, which is the clinically evident accumulation of interstitial fluid. Pitting characteristics reflect the viscosity of the edema fluid, based primarily on its protein concentration.^{9,20} When protein concentration is low, as in heart failure, pitting and recovery occur within a few seconds. In lymphedema, protein levels are higher and nonpitting is more typical. Not depicted below is *capillary leak syndrome*, in which protein leaks into the interstitial space, seen in burns, angioedema, snake bites, and allergic reactions.



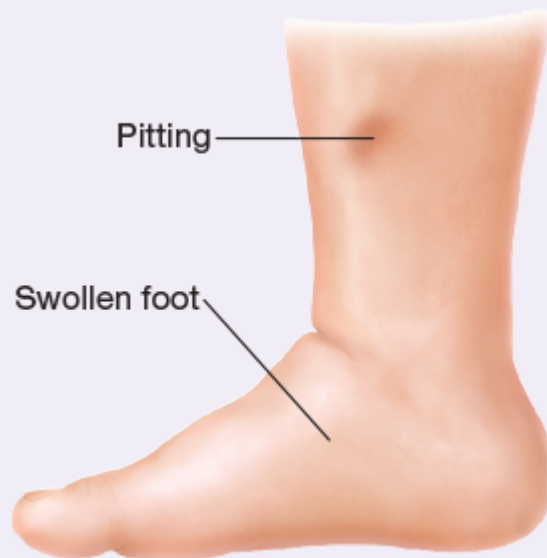

Pitting Edema

Edema is a soft, bilateral palpable swelling from increased interstitial fluid volume and retention of salt and water, demonstrated by pitting after 1 to 2 seconds of thumb pressure on the anterior tibiae and feet. Pitting edema occurs in several conditions: when legs are dependent from prolonged standing or sitting, which leads to increased hydrostatic pressure in the veins and capillaries; heart failure leading to decreased cardiac output; nephrotic syndrome, cirrhosis, or malnutrition leading to low albumin and decreased intravascular colloid oncotic pressure; and with selected medications.



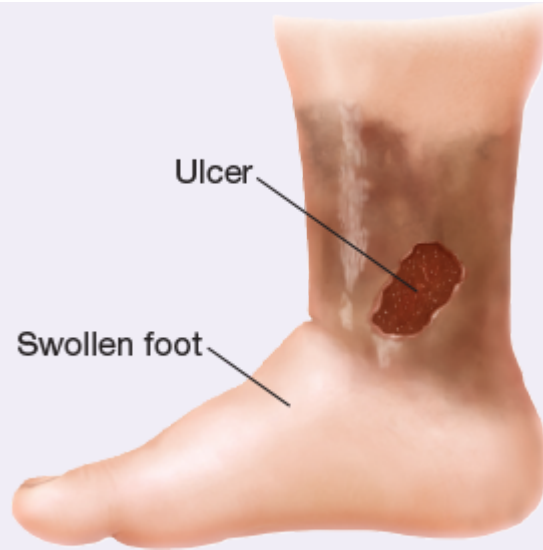

Chronic Venous Insufficiency

Edema is soft, with pitting on pressure, and occasionally bilateral. Look for brawny changes and skin thickening, especially near the ankle. Ulceration, brownish pigmentation, and edema in the feet are common. It arises from chronic obstruction and incompetent valves in the deep venous system. (See also [Table 17-2](#), Painful Peripheral Vascular Disorders and Their Mimics, pp. 584–587.)



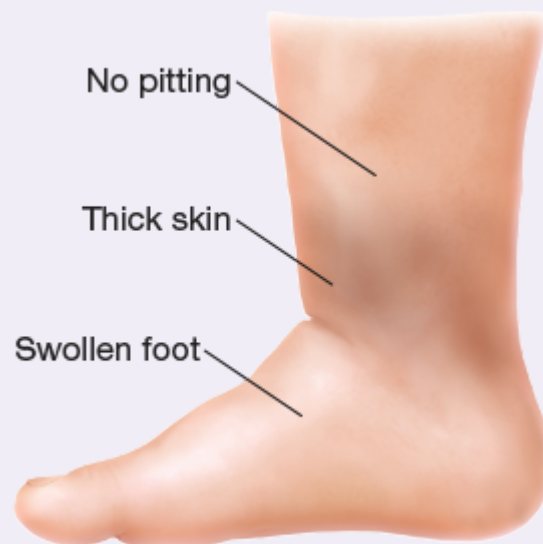

Lymphedema

Edema is initially soft and pitting, then becomes indurated, hard, and nonpitting. Skin is markedly thickened; ulceration is rare. There is no pigmentation. Edema often occurs bilaterally in the feet and toes. Lymphedema arises from interstitial accumulation of protein-rich fluid when lymph channels are infiltrated or obstructed by tumor, fibrosis, or inflammation, or disrupted by axillary node dissection and/or radiation.

Table 17-2. Painful Peripheral Vascular Disorders and Their Mimics

Problem	Process	Location of Pain	Timing	Factors That Aggravate	Factors That Relieve	Associated Manifestations
Arterial Disorders <i>Raynaud Phenomenon: Primary and Secondary</i> ²⁴	<i>Raynaud phenomenon, primary:</i> Episodic reversible vasoconstriction in the fingers and toes, usually triggered by cold temperatures (capillaries are normal); no definable cause <i>Raynaud phenomenon, secondary:</i> symptoms/signs related to autoimmune diseases—scleroderma, systemic lupus erythematosus, mixed connective tissue disease; cryoglobulinemia; also, to occupational vascular injury; drugs	Distal portions of one or more fingers Pain is usually not prominent unless fingertip ulcers develop; numbness and tingling are common	Relatively brief (minutes), but recurrent	Exposure to cold, emotional upset	Warm environment	<i>Primary:</i> Distinct digital color changes of pallor, cyanosis, and hyperemia (redness); no necrosis <i>Secondary:</i> More severe, with ischemia, necrosis, and loss of digits; capillary loops are distorted
<i>Peripheral Arterial Disease</i>	Atherosclerotic disease leading to obstruction of peripheral arteries causing exertional claudication (muscle pain relieved by rest) and atypical leg pain; may progress to ischemic pain at rest	Usually calf muscles, but also occurs in the buttock, hip, thigh, or foot, depending on the level of obstruction; rest pain may be distal in the toes or forefoot	May be brief if relieved by rest; if there is rest pain, may be persistent and worse at night	Exercise such as walking; if rest pain, leg elevation and bedrest	Rest usually stops the pain in 1–3 min; rest pain may be relieved by walking (increases perfusion), sitting with legs dependent	Local fatigue, numbness, progressing to cool dry hairless skin, trophic nail changes, diminished to absent pulses, pallor with elevation, ulceration, gangrene (see p. 569)
<i>Acute Arterial Occlusion</i>	Embolism or thrombosis	Distal pain, usually involving the foot and leg	Sudden onset; associated symptoms may occur without pain			Coldness, numbness, weakness, absent distal pulses
Venous Disorders (Lower Extremity) <i>Superficial Phlebitis and Superficial Vein Thrombosis</i>	Involves inflammation of a superficial vein (<i>superficial phlebitis</i>), at times with venous thrombosis (<i>superficial vein thrombosis</i> when clot confirmed by imaging)	Pain and tenderness along the course of a superficial vein, most often in the saphenous system	An acute episode lasting days or longer	Immobility, venous stasis and chronic venous disease, venous procedure (such as IV cannula placement), obesity	Supportive care, walking; measures prompted by further testing	Local induration, erythema; if palpable nodules or cords, consider superficial or deep vein thrombosis, both associated with significant risk of DVT and PE
<i>Deep Venous Thrombosis (DVT)</i>	DVT and PE are disorders of venous thromboembolic disease (VTE); DVTs are distal, limited to the deep calf veins, or proximal, in the popliteal, femoral, or iliac veins	Classically, painful or painless calf swelling with erythema; signs correlate poorly with site of thrombosis	Often hard to determine due to lack of symptoms; one-third of untreated calf DVTs extend proximally	Immobilization or recent surgery, lower extremity trauma, pregnancy or postpartum state, hypercoagulable state (e.g., nephrotic syndrome, malignancy)	Antithrombotic and thrombolytic therapy	Asymmetric calf diameters more diagnostic than palpable cord or tenderness over femoral triangle; high risk of PE (50% with proximal DVT)
<i>Chronic Venous Insufficiency (Deep)</i>	More severe form of chronic venous disease, with chronic venous engagement from venous occlusion or incompetent venous valves	Diffuse aching of the leg(s), skin erythema which slowly progresses to brownish discoloration	Chronic, increasing as the day wears on	Prolonged standing, sitting with legs dependent	Limb elevation, walking	Chronic edema, pigmentation, swelling, and possibly ulceration, especially if advanced age, pregnancy, increased weight, prior history, or trauma (see p. 575)
Thromboangiitis Obliterans (Buerger Disease)	Inflammatory nonatherosclerotic occlusive disease of small- to medium-sized arteries and veins, especially in smokers; occluding thrombus spares the blood vessel wall	Often digit or toe pain progressing to ischemic ulcerations	Ranges from brief recurrent to chronic persistent pain	Exercise	Rest; smoking cessation	May progress to gangrene at tips of digits; can move proximally, with migratory phlebitis and tender nodules along blood vessels; usually involves at least two limbs
Compartment Syndrome	Pressure builds from trauma or bleeding into one of the four major muscle compartments between the knee and ankle; each compartment is enclosed by fascia that limits expansion to accommodate increasing pressure	Tight, bursting pain in calf muscles, usually in the anterior tibial compartment, sometimes with overlying dusky red skin	Several hours if acute (pressure must be relieved to avert necrosis); during exercise if chronic	Acute: Anabolic steroids; surgical complication; crush injury Chronic: Occurs with exercise	Acute: Surgical incision to relieve pressure Chronic: Avoiding exercise; ice, elevation	Tingling, burning sensations in calf; muscles may feel tight, full; numbness, paralysis if unrelieved
Acute Lymphangitis	Acute infection, usually from <i>Streptococcus pyogenes</i> or <i>Staphylococcus aureus</i> , spreading up the lymphatic channels from distal portal of entry such as skin abrasion, ulcer, or dog bite	An arm or a leg	An acute episode lasting day or longer			Red streak(s) on the skin, with tenderness, enlarged, tender lymph nodes, and fever
Mimics (Primarily of Acute Superficial Thrombophlebitis) <i>Acute Cellulitis</i>	Acute bacterial infection of the skin and subcutaneous tissues, most commonly from beta-hemolytic streptococci (<i>erysipelas</i>) and <i>S. aureus</i>	In the arms, legs, or elsewhere	An acute episode lasting days or longer			Erythema, edema, and warmth <i>Erysipelas:</i> Lesion raised and demarcated from skin; involves upper dermis, lymphatics <i>Cellulitis:</i> Involves deeper dermis, adipose tissue; may include enlarged, tender lymph nodes and fever
<i>Erythema Nodosum</i>	Painful raised, bilateral erythematous lesions from inflammation of subcutaneous fat tissue, seen in systemic conditions such as pregnancy, sarcoidosis, tuberculosis, streptococcal infections, inflammatory bowel disease, medications (oral contraceptives)	Anterior pretibial surfaces of both lower legs; can also appear on extensor arms, buttocks, and thighs	Pain associated with a series of lesions over 2–8 wk			2–5-cm lesions, initially elevated, bright red then fade to violet or red-brown; do not ulcerate; often with polyarthralgia, fever, malaise

Table 17-3. Chronic Insufficiency of Arteries and Veins

Chronic Arterial Insufficiency Chronic Venous Insufficiency

(Advanced)

(Advanced)



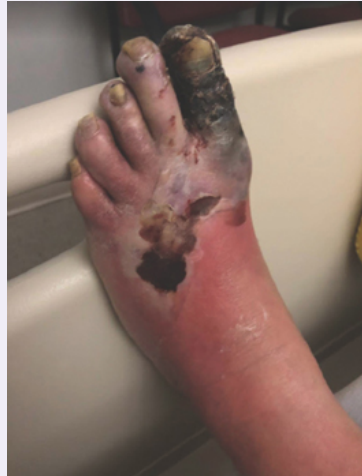

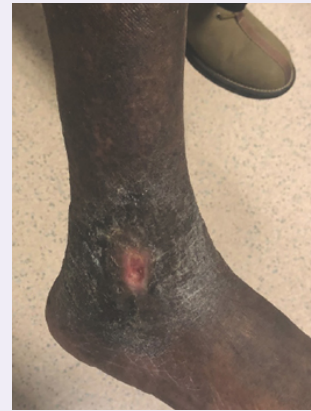

Pain	Intermittent claudication, progressing to pain at rest	Often painful
Mechanism	Tissue ischemia	Venous stasis and hypertension
Pulses	Decreased or absent	Normal, though may be difficult to feel through edema
Color	Pale, especially on elevation; dusky red on dependency	Normal, or cyanotic on dependency; petechiae and then brown pigmentation appear with chronicity
Temperature	Cool	Normal
Edema	Absent or mild; may develop as the patient tries to relieve rest pain by lowering the leg	Present, often marked
Skin Changes	Trophic changes: thin, shiny, atrophic skin; loss of hair over the foot and toes; nails thickened and ridged	Often brown pigmentation around the ankle, stasis dermatitis, and possible thickening of the skin and narrowing of the leg as scarring develops
Ulceration	If present, involves toes or points of trauma on feet	If present, develops at sides of ankle, especially medially
Gangrene	May develop	Does not develop

Source of photos: Courtesy of Daniel Han, MD.

Table 17-4. Common Ulcers of the Ankles and Feet



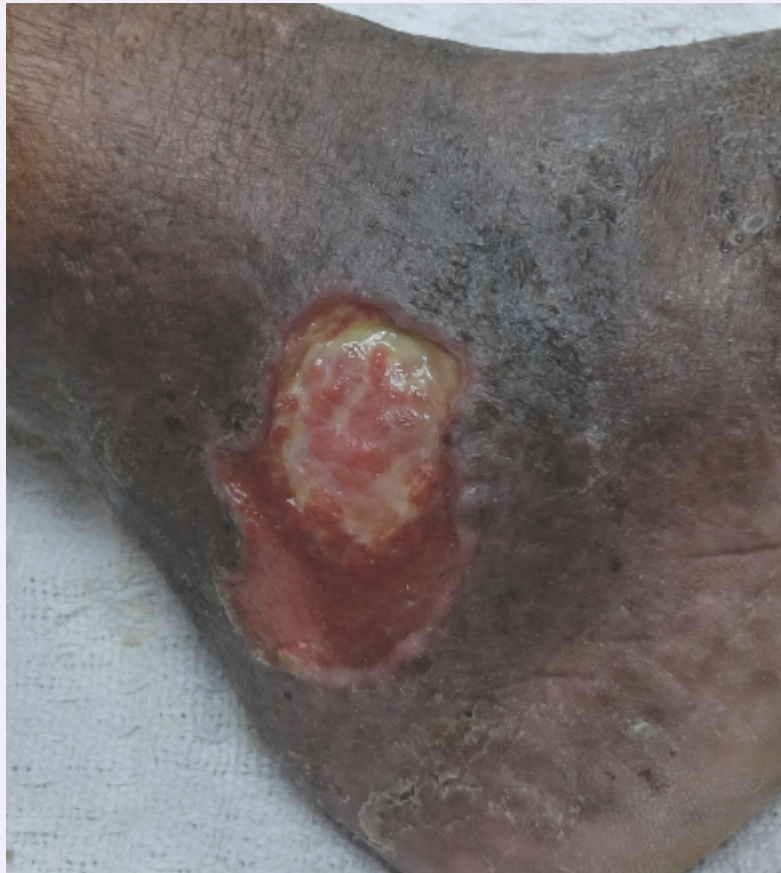

Chronic Venous Insufficiency

This condition usually appears over the medial and sometimes the lateral malleolus. The ulcer contains small, painful granulation tissue and fibrin; necrosis or exposed tendons are rare. Borders are irregular, flat, or slightly steep. Pain affects quality of life in 75% of patients. Associated findings include edema, reddish pigmentation and purpura, venous varicosities, the eczematous changes of stasis dermatitis (redness, scaling, and pruritus), and at times cyanosis of the foot when dependent. Gangrene is rare.



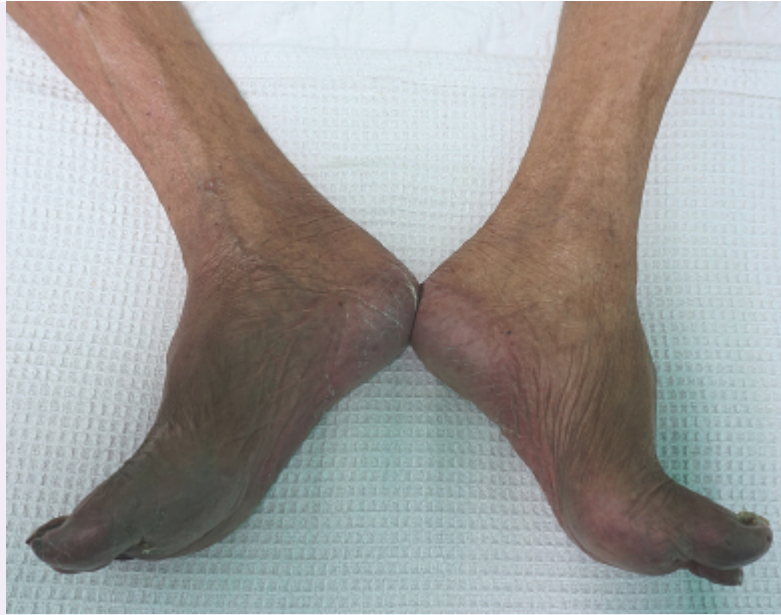

Arterial Insufficiency

This condition occurs in the toes, feet, or possibly areas of trauma (e.g., the shins). Surrounding skin shows no callus or excess pigment, although it may be atrophic. Pain often is severe unless masked by neuropathy. May be accompanied by gangrene, along with decreased pulses, trophic changes, foot pallor on elevation, and dusky rubor on dependency.



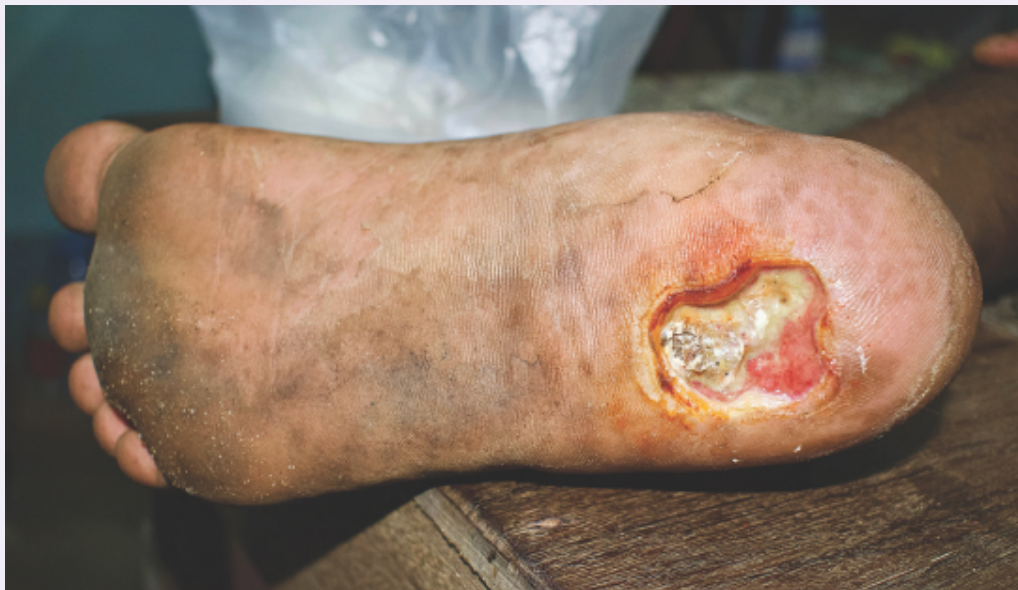

Neuropathic Ulcer

This condition develops in pressure points of areas with diminished sensation; seen in diabetic neuropathy, neurologic disorders, and Hansen disease. The surrounding skin is calloused. There is no pain, so the ulcer may go unnoticed. In uncomplicated cases, there is no gangrene. Associated signs include decreased sensation and absent ankle jerks.

Source of photos: Chronic Venous Insufficiency—Shutterstock photo by Casa nayafana; Arterial Insufficiency—Shutterstock photo by Alan Nissa; Neuropathic Ulcer—Shutterstock photo by Zay Nyi Nyi.

REFERENCES

1. Mitchell RN. [Chapter 11](#): Blood vessels. In: Kumar VK, Abbas AK, Aster JC, eds. *Robbins and Cotran Pathologic Basis of Disease*. 9th ed. Philadelphia, PA: Saunders/Elsevier; 2015.
2. Libby P. Mechanisms of disease: mechanisms of acute coronary syndromes and their implications for therapy. *N Engl J Med*. 2013;368(21):2004–2013.
3. Libby P. Chapter 291e: The pathogenesis, prevention, and treatment of atherosclerosis. In: Kasper DL, Fauci AS, Hauser SL, et al., eds. *Harrison's Principles of Internal Medicine*. 19th ed. New York: McGraw-Hill Education; 2015.
4. Ketelhuth DF, Hansson GK. Modulation of autoimmunity and atherosclerosis-common targets and promising translational approaches against disease. *Circ J*. 2015;79(5):924–933.
5. Levick JR, Michel CC. Microvascular fluid exchange and the revised Starling principle. *Cardiovasc Res*. 2010;87(2):198–210.
6. Woodcock TE, Woodcock TM. Revised Starling equation and the glycocalyx model of transvascular fluid exchange: an improved paradigm for prescribing intravenous fluid therapy. *Br J Anaesth*. 2012;108(3):384–394.
7. Reed RK, Rubin K. Transcapillary exchange: role and importance of the interstitial fluid pressure and the extracellular matrix. *Cardiovasc Res*. 2010;87(2):211–217.
8. Braunwald E, Loscalzo J. Chapter 50: Edema. In: Kasper DL, Fauci AS, Hauser SL, et al., eds. *Harrison's Principles of Internal Medicine*. 19th ed. New York: McGraw-Hill Education; 2015.
9. Grada AA, Phillips TJ. Lymphedema: diagnostic workup and management. *J Am Acad Dermatol*. 2017;77(6):995–1006.
10. Lin JS, Olson CM, Johnson ES, et al. The ankle-brachial index for peripheral artery disease screening and cardiovascular disease prediction among asymptomatic adults: a systematic evidence review for the U.S. Preventive Services Task Force. *Ann Intern Med*. 2013;159(5):333–341.
11. Rooke TW, Hirsch AT, Misra S, et al; American College of Cardiology Foundation Task Force; American Heart Association Task Force. Management of patients with peripheral artery disease (compilation of 2005 and 2011 ACCF/AHA Guideline Recommendations): a report of the American College of Cardiology Foundation/American Heart Association Task Force on Practice Guidelines. *J Am Coll Cardiol*. 2013;61(14):1555–1570.
12. McDermott MM. Lower extremity manifestations of peripheral artery disease: the pathophysiologic and functional implications of leg ischemia. *Circ Res*. 2015;116(9):1540–1550.
13. Kent KC. Clinical practice. Abdominal aortic aneurysms. *N Engl J Med*. 2014;371(22):2101–2108.
14. Hertzner NR. A primer on infrarenal abdominal aortic aneurysms. *F1000Res*. 2017;6:1549.
15. Gerhard-Herman MD, Gornik HL, Barrett C, et al. A2016 AHA/ACC guideline on the management of patients with lower extremity peripheral artery disease: a report of the American College of

Cardiology/American Heart Association Task Force on Clinical Practice Guidelines. *J Am Coll Cardiol*. 2017;69(11):e71–e126.

16. Lurie J, Tomkins-Lane C. Management of lumbar spinal stenosis. *BMJ*. 2016;352:h6234.
17. Anderson FA Jr, Zayaruzny M, Heit JA, et al. Estimated annual numbers of US acute-care hospital patients at risk for venous thromboembolism. *Am J Hematol*. 2007;82(9):777–782.
18. Goodacre S, Sutton AJ, Sampson FC. Meta-analysis: The value of clinical assessment in the diagnosis of deep venous thrombosis. *Ann Intern Med*. 2005;143(2):129–139.
19. Kucher N. Clinical practice. Deep-vein thrombosis of the upper extremities. *N Engl J Med*. 2011;364(9):861–869.
20. McGee S. Chapter 52: Peripheral vascular disease; Chapter 54: Edema and deep vein thrombosis. *Evidence-based Physical Diagnosis*. 3rd ed. Philadelphia, PA: Elsevier; 2012: pp. 459–465, 470–476.
21. Shen JH, Chen HL, Chen JR, et al. Comparison of the Wells score with the revised Geneva score for assessing suspected pulmonary embolism: a systematic review and meta-analysis. *J Thromb Thrombolysis*. 2016;41(3):482–492.
22. Decousus H, Frappé P, Accassat S, et al. Epidemiology, diagnosis, treatment and management of superficial-vein thrombosis of the legs. *Best Pract Res Clin Haematol*. 2012;25(3):275–284.
23. Spandorfer J, Galanis T. In the clinic. Deep vein thrombosis. *Ann Intern Med*. 2015;162(9):ITC1.
24. Klein S, Hage JJ. Measurement, calculation, and normal range of the ankle-arm index: a bibliometric analysis and recommendation for standardization. *Ann Vasc Surg*. 2006;20(2):282–292.
25. Measuring and Understanding the Ankle Brachial Index (ABI). Stanford Medicine 25. Available at <http://stanfordmedicine25.stanford.edu/the25/ankle.html>. Accessed April 25, 2018.
26. Barbeau GR, Arsenault F, Dugas L, et al. Evaluation of the ulnopalmar arterial arches with pulse oximetry and plethysmography: comparison with the Allen's test in 1010 patients. *Am Heart J*. 2004;147(3):489–493.
27. Fowkes FG, Aboyans V, Fowkes FJ, et al. Peripheral artery disease: epidemiology and global perspectives. *Nat Rev Cardiol*. 2017;14(3):156–170.
28. Kalbaugh CA, Kucharska-Newton A, Wruck L, et al. Peripheral artery disease prevalence and incidence estimated from both outpatient and inpatient settings among medicare fee-for-service beneficiaries in the Atherosclerosis Risk in Communities (ARIC) Study. *J Am Heart Assoc*. 2017;6(5):e003796.
29. Gerhard-Herman MD, Gornik HL, Barrett C, et al. 2016 AHA/ACC guideline on the management of patients with lower extremity peripheral artery disease: executive summary: a report of the American College of Cardiology/American Heart Association Task Force on Clinical Practice Guidelines. *J Am Coll Cardiol*. 2017;69(11):1465–1508.
30. Guirguis-Blake J, Evans CV, Redmond N, et al. Screening for peripheral artery disease using the ankle-brachial index. Updated evidence report and systematic review for the U.S. Preventive Services Task Force. *JAMA*. 2018;320(2):184–196.
31. US Preventive Services Task Force; Curry SJ, Krist AH, et al. Screening for peripheral artery disease and cardiovascular disease risk assessment with the ankle-brachial index in adults: U.S. Preventive Services Task Force recommendation statement. *JAMA*. 2018;320(2):177–183.

32. Writing Committee Members; Gerhard-Herman MD, Gornik HL, et al. 2016 AHA/ACC Guideline on the Management of Patients with Lower Extremity Peripheral Artery Disease: Executive Summary. *Vasc Med*. 2017;22(3):NP1–NP43.
33. Rooke TW, Hirsch AT, Misra S, et al. Management of patients with peripheral artery disease (compilation of 2005 and 2011 ACCF/AHA Guideline Recommendations): a report of the American College of Cardiology Foundation/American Heart Association Task Force on Practice Guidelines. *J Am Coll Cardiol*. 2013;61(14):1555–1570.
34. Guirguis-Blake JM, Beil TL, Sender CA, et al. Ultrasonography screening for abdominal aortic aneurysm: a systematic evidence review for the U.S. Preventive Services Task Force. *Ann Intern Med*. 2014;160(5):321–329.
35. US Preventive Services Task Force; Owens DK, Davidson KW, et al. Screening for abdominal aortic aneurysm: US Preventive Services Task Force Recommendation Statement. *JAMA*. 2019;322(22):2211–2218.

CHAPTER 18

Breasts and Axillae

The Bates' suite offers these additional resources to enhance learning and facilitate understanding of this chapter:

- *Bates' Pocket Guide to Physical Examination and History Taking*, 9th edition
- *Bates' Visual Guide to Physical Examination* (Vol. 12: Breasts and Axillae)
- thePoint online resources, for students and instructors:
<http://thepoint.lww.com>

ANATOMY AND PHYSIOLOGY

Female Breast

Anatomy.

The female breast lies against the anterior thoracic wall, extending from the clavicle and second rib down to the sixth rib, and from the sternum across to the midaxillary line. The breast overlies the *pectoralis major* and, at its inferior and lateral margins, the *serratus anterior* (Fig. 18-1).

The *glandular tissue* of the breast is divided into 15 to 20 segments, or *lobes*, which converge in a radial fashion as *lactiferous ducts* and *sinuses* before opening on the surface of the nipple and areola. Each lactiferous duct drains a lobe that is made up of 20 to 40 smaller *lobules*, which consist of milk-secreting tubuloalveolar glands. Adipose tissue surrounds the breast, predominantly in the superficial and peripheral areas.

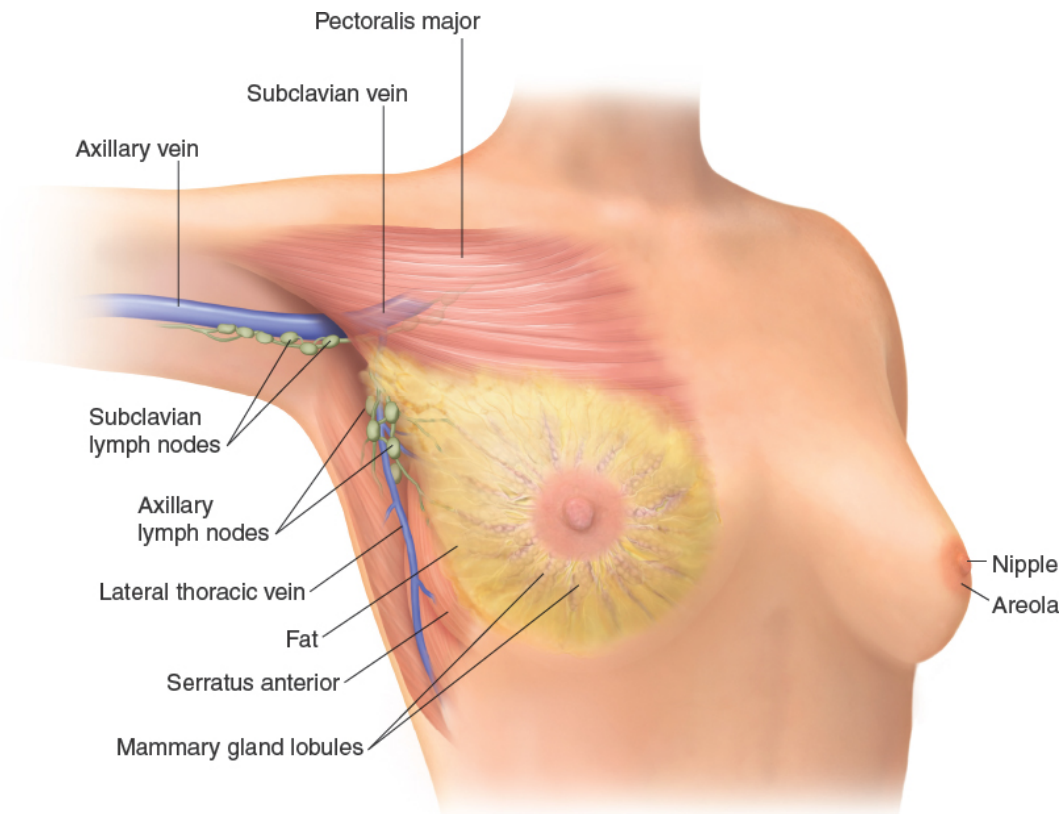

FIGURE 18-1. Female breast.

The surface of the *areola* has small, rounded elevations formed by *sebaceous glands* (called **Montgomery glands**), sweat glands, and accessory areolar glands (Fig. 18-2). A few hairs are often seen on the areola. During pregnancy, the sebaceous glands produce an oily secretion that serves as a protective lubricant for the areola and nipple during lactation.

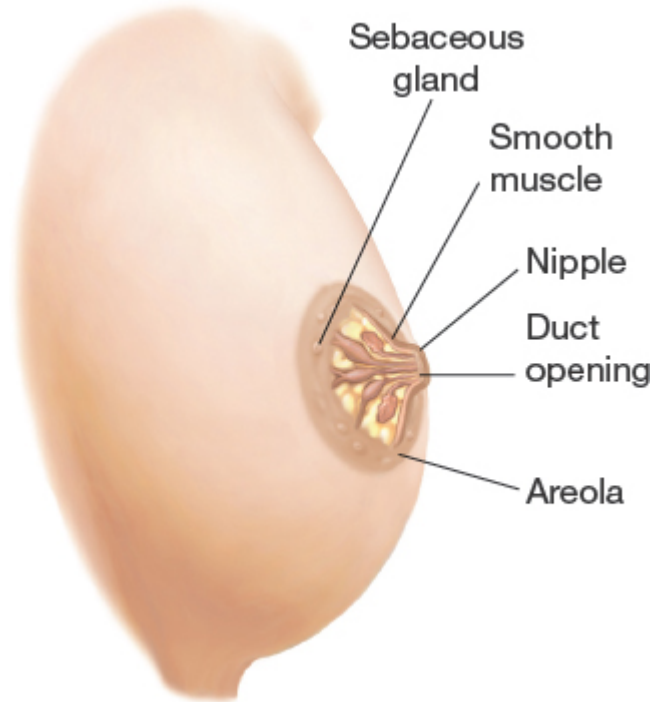

FIGURE 18-2. Nipple and areola.

There are two fascial layers of the breast. The *superficial fascia* lies deep to the dermis, and the *deep fascia* lies anterior to the pectoralis major muscle. The breast is attached to the skin by suspensory **Cooper ligaments**, fibrous bands that travel through the breast and insert perpendicular to the dermis (Fig. 18-3).¹

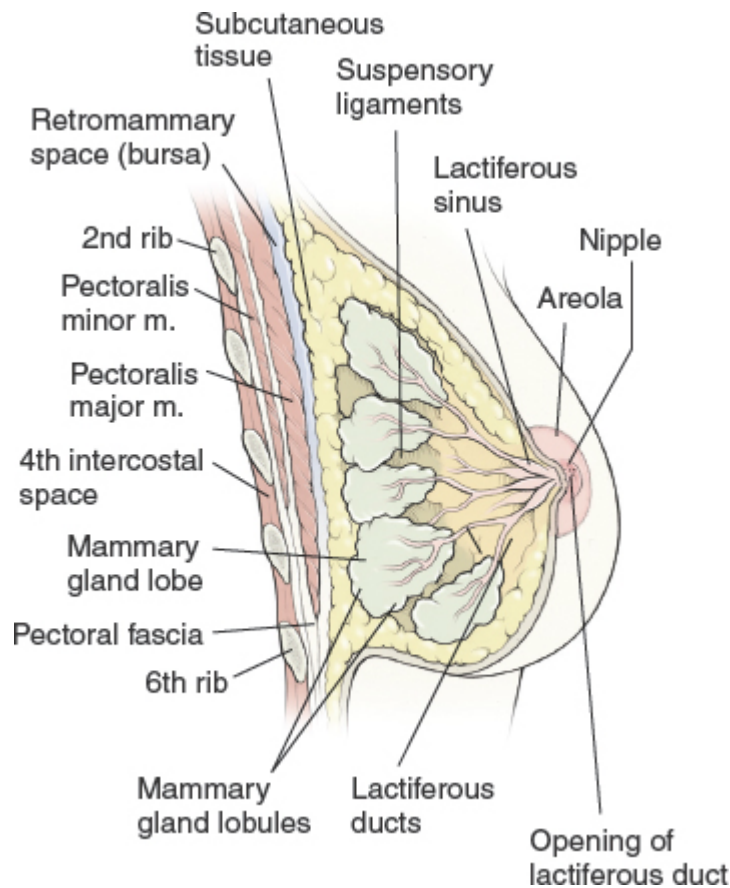

FIGURE 18-3. Sagittal section of female breast. (From Tank PW. *Grant's Dissector*. 15th ed. Wolters Kluwer Health/Lippincott Williams & Wilkins; 2013, [Fig. 2-6](#).)

Occasionally, one or more extra or **supernumerary nipples** are located along the “milk line” ([Fig. 18-4](#)). Usually, only a small nipple and areola are present, often mistaken for a common mole. They may be familial, and, in the absence of associated glandular tissue, there is little evidence of association with other congenital anomalies. Those containing glandular tissue occasionally show increased pigmentation, swelling, tenderness, or even lactation during puberty, menstruation, or pregnancy and can be associated with other congenital anomalies, mainly renal and thoracic.² Treatment is recommended if there is diagnostic ambiguity, cosmetic concerns, or possible pathology.³

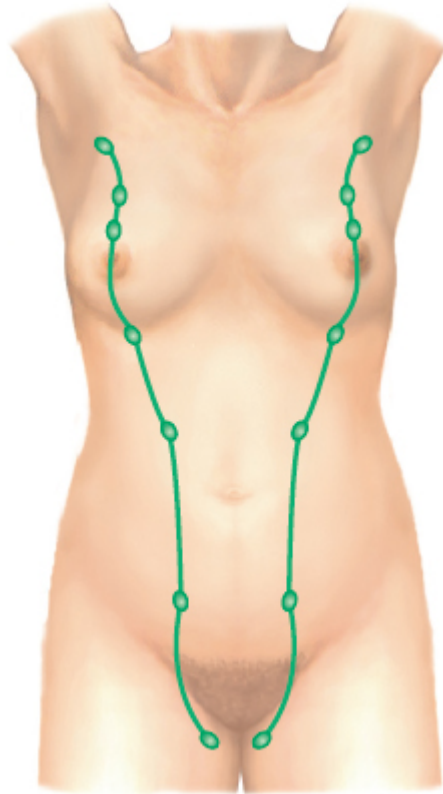

FIGURE 18-4. Milk lines.

To describe clinical findings, the breast is often divided into four quadrants based on horizontal and vertical lines crossing at the nipple ([Fig. 18-5](#)). A fifth area, the axillary tail of breast, sometimes termed the “*tail of Spence*,” extends laterally across the anterior axillary fold. Alternatively, findings can be localized as the time on the face of a clock (e.g., 3 o’clock) and the distance in centimeters from the nipple.

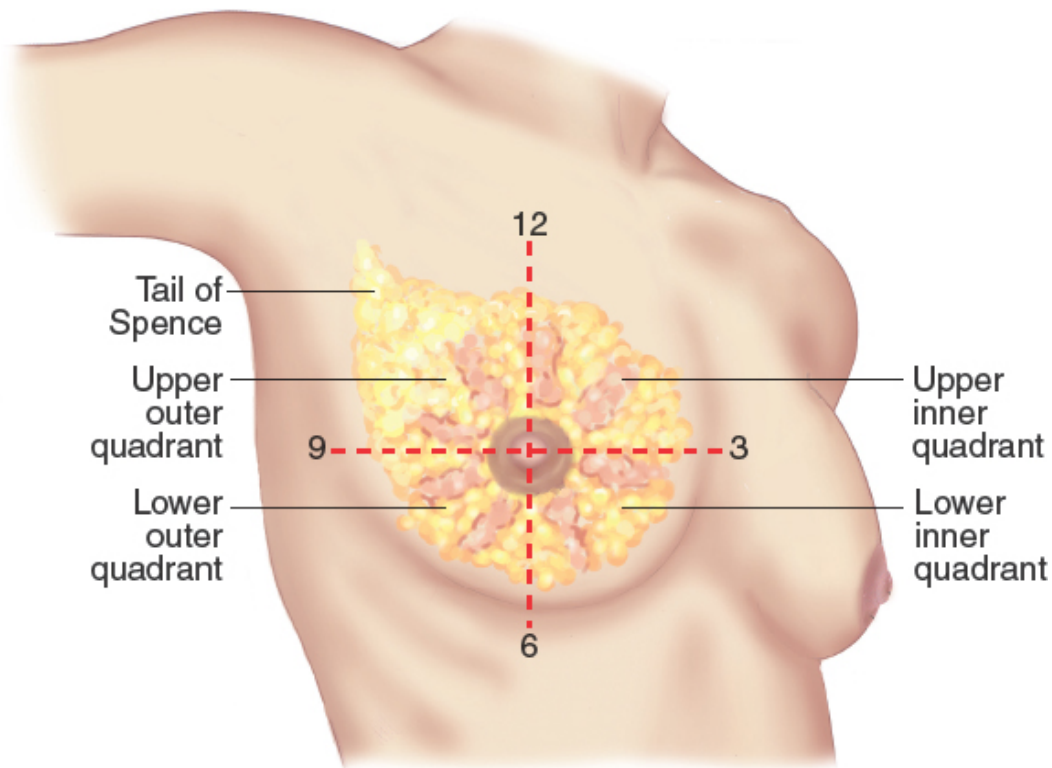

FIGURE 18-5. Breast quadrants and tail of Spence.

Physiology.

The female breast is a hormonally sensitive tissue, responsive to the changes of monthly cycling and aging. The adult breast may be soft, but it often feels granular, nodular, or lumpy. This uneven texture is normal *physiologic nodularity*. It is often bilateral and may occur throughout the breast or only in some areas. The nodularity may increase before menses, a time when breasts often enlarge and become tender or even painful. In addition, the composition of the breast varies with age, nutritional status, pregnancy, exogenous hormone use, and other factors. After menopause, there is atrophy of glandular tissue, and a notable decrease in the number of lobules. For breast changes during adolescence and pregnancy, see pp. 1048–1049 ([Chapter 25](#), Children: Infancy through Adolescence) and p. 1087 ([Chapter 26](#), Pregnant Woman).

Both the nipple and the areola are supplied with smooth muscle that contracts to express milk from the ductal system during breastfeeding. Rich sensory innervation, especially in the nipple, triggers *milk letdown* following neurohormonal stimulation from infant sucking. Tactile stimulation of the

area, including the breast examination, makes the nipple smaller, firmer, and more erect and causes the areola to pucker and wrinkle. These smooth muscle reflexes are normal and should not be mistaken for signs of breast disease.

Axilla

The axilla is a pyramidal structure defined by the axillary vein superiorly, the latissimus dorsi muscle laterally, and the serratus anterior muscle medially.⁴ Three important nerves course through the axilla; these include the thoracodorsal nerve, the long thoracic nerve, and the intercostobrachial nerve. The *thoracodorsal nerve* supplies the latissimus dorsi muscle, while the *long thoracic nerve* innervates the serratus anterior muscle. The *intercostobrachial nerve* is a sensory nerve that innervates the skin of the axilla and upper medial arm.⁵

The axillary lymph nodes are arranged in six groups (Fig. 18-6).⁵ They lie along the chest wall, usually high in the axilla, midway between the anterior and posterior axillary folds. Of these, the central nodes are most likely to be palpable during physical examination.

The lymphatic drainage of the breast is of great importance in the spread of carcinoma, and about three-quarters of it is to the axillary nodes.

- *Anterior (pectoral) group*: Lying along the lower border of the pectoralis minor behind the pectoralis major, these nodes receive lymph vessels from the lateral quadrants of the breast and superficial vessels from the anterolateral abdominal wall above the level of the umbilicus.
- *Posterior (subscapular) group*: Lying in front of the subscapularis muscle, these nodes receive superficial lymph vessels from the back, down as far as the level of the iliac crests.
- *Lateral (humeral or deep) group*: Lying along the medial side of the axillary vein, these nodes receive most of the lymph vessels of the upper limb (except those superficial vessels draining the lateral side).

- *Central group*: Lying in the center of the axilla in the axillary fat, these nodes receive lymph from the above three groups. Nodes are also located between the pectoralis minor and pectoralis major muscles in an area called the Rotter space (**Rotter's nodes**).
- *Apical (terminal) group*: Lying at the apex of the axilla at the lateral border of the first rib, these nodes receive the efferent lymph vessels from all the other axillary nodes. **The apical nodes are the final common pathway for all of the axillary lymph nodes.**
- *Infraclavicular (deltopectoral) group*: These nodes are not strictly axillary nodes because they are located outside the axilla. They lie in the groove between the deltoid and pectoralis major muscles and receive superficial lymph vessels from the lateral side of the hand, forearm, and arm.

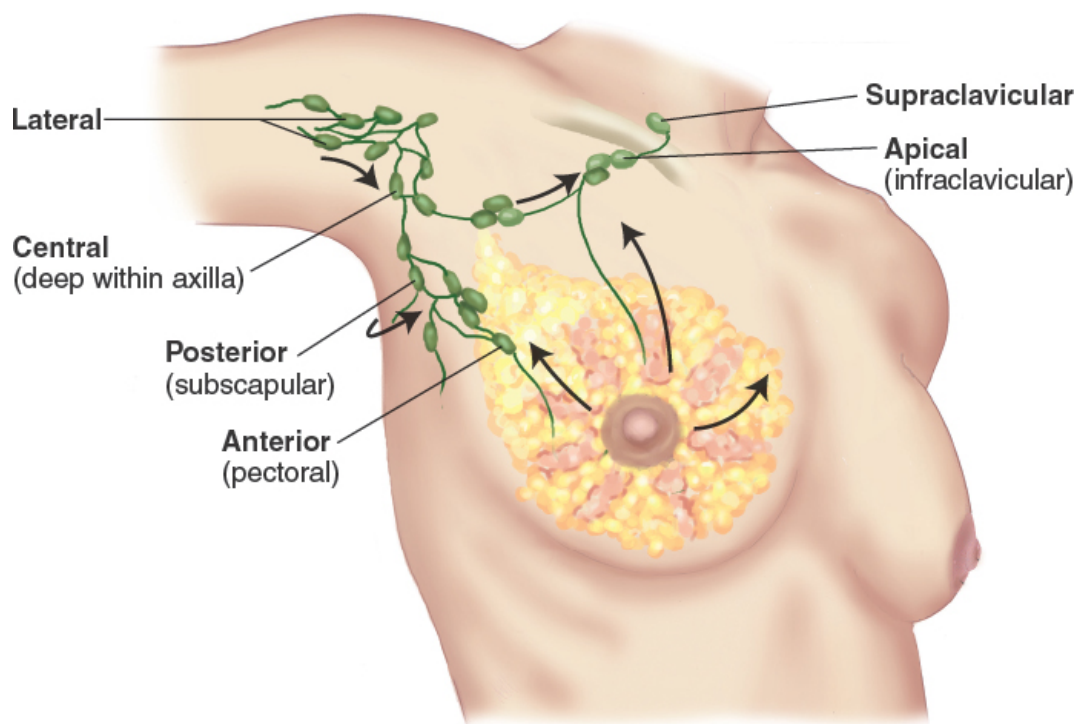

FIGURE 18-6. Direction of lymph flow.

Male Breast

The male breast consists chiefly of a small nipple and areola overlying a thin disc of undeveloped breast tissue consisting primarily of ducts. In the

absence of estrogen and progesterone stimulation, ductal branching and development of lobules are lacking, and it is difficult to distinguish male breast tissue from the pectoralis muscle of the chest wall.⁶

Some men develop benign breast enlargement from **gynecomastia**, a proliferation of palpable glandular tissue generally defined as more than 2 cm, or *pseudogynecomastia*, an accumulation of subareolar fat. Causes of gynecomastia include increased estrogen, decreased testosterone, and medication side effects.⁷

HEALTH HISTORY: GENERAL APPROACH

You can elicit concerns about the breasts during the history or later during the physical examination. Ask if the patient has had any *lumps, pain, or nipple discharge* of her breasts. **These are the most common breast-related complaints.** If a patient presents with a breast complaint, it is important to determine the nature and duration of the problem. If a patient reports a lump or pain, ask about the location within the breast, so that your examination can focus on this area. Always ask if the problem occurs, or is worse, at certain times of the menstrual cycle, since many benign breast complaints are related to hormonal changes. This may also be a good time to enhance her awareness of screening guidelines.

Common or Concerning Symptoms

- Breast lump or mass
- Breast discomfort or pain
- Nipple discharge

Breast Lump or Mass

Palpable lumps or nodularity and premenstrual enlargement and tenderness are common.⁸ If your patient reports a lump or mass, identify the precise location, how long it has been present, if there is any history of trauma, if it is

tender, and if there has been any change in size or variation within the menstrual cycle. Ask if there has been any change in breast contour, dimpling, swelling, or puckering of the skin over the breasts. Also, ask about changes of the nipple including skin changes, itchiness, redness, or flakiness. Obtaining a family history of breast cancer and other cancers and additional risk factors, such as age at menarche, age at first birth, age at menopause, prior breast biopsies, and use of hormonal medications are also important.

Lumps may be physiologic or pathologic, ranging from cysts and fibroadenomas to breast cancer.⁹ See Table 18-1, Common Breast Masses, p. 610 and Table 18-2, Visible Signs of Breast Cancer, p. 611.

Breast Discomfort or Pain

Breast pain alone (**mastodynia** or **mastalgia**) is not typically a sign of breast cancer. Determine if the pain is *diffuse* (defined as involving >25% of the breast) or *focal* (involving <25% of the breast), *cyclic* (pain that occurs prior to menses and generally resolved at the completion of the menstrual period) or *noncyclic*, or related to medications.¹⁰

Medications associated with breast pain include hormone replacement therapy; psychotropic drugs such as selective serotonin reuptake inhibitors; and haloperidol spironolactone, and digoxin.⁸

Nipple Discharge

Ask about any discharge from the nipples and when it occurs. It is important to differentiate *physiologic discharge* from *pathologic discharge*. Physiologic hypersecretion is seen in pregnancy, lactation, chest wall stimulation, sleep, and stress. If the discharge is spontaneous, note its color, quantity, and frequency of occurrence.

Nipple discharge is more likely to be pathologic when it is bloody or serous, unilateral, spontaneous, associated with a mass, and occurring in women age ≥ 40 years.⁶ True *galactorrhea*, or the discharge of milk-containing fluid

unrelated to pregnancy or lactation, is most commonly caused by hyperprolactinemia.^{11,12}

PHYSICAL EXAMINATION: GENERAL APPROACH

As in any examination, you should begin by taking a courteous, gentle approach. The best time for breast examination in a patient who is still menstruating is 5 to 7 days *after* the onset of menstruation because breasts tend to swell and become more nodular before menses from increasing estrogen stimulation. For postmenopausal women and for men, any time is appropriate. Nodules appearing during the premenstrual phase should be re-evaluated after the onset of menstruation.

Let patients know that an adequate breast examination, especially inspection, initially requires full exposure of both breasts. However, later in the examination, you may cover one breast while you are examining the other. It is also important to let patients know that you will be asking them to assume various positions to properly examine specific areas of the entire breast including the tail, periphery, and axilla. Warming hands under warm water or by rubbing together is also a nice gesture. It is advisable that you adopt a standardized approach, especially for palpation, and to use a systemic up-and-down search pattern, varying palpation pressure, and a circular motion with the fingerpads in the breast examination.^{13,14}

TECHNIQUES OF EXAMINATION

Key Components of the Breasts and Axillae Examination

In women:

- Inspect the breasts in four views: arms at sides, arms over head, arms pressed against hips, and leaning forward (skin appearance, size, symmetry, contour, nipple characteristics).

- Palpate the breasts (consistency, tenderness, nodules, nipple for color, consistency, and quantity of any discharge).
- Inspect the axillae (rash, irritation, infection, unusual pigmentation).
- Palpate the axillary nodes (size, shape, delimitation, mobility, consistency, and any tenderness).

In men:

- Inspect the nipple and areola (nodules, swelling, ulceration).
- Palpate the areola and breast tissue (nodules).

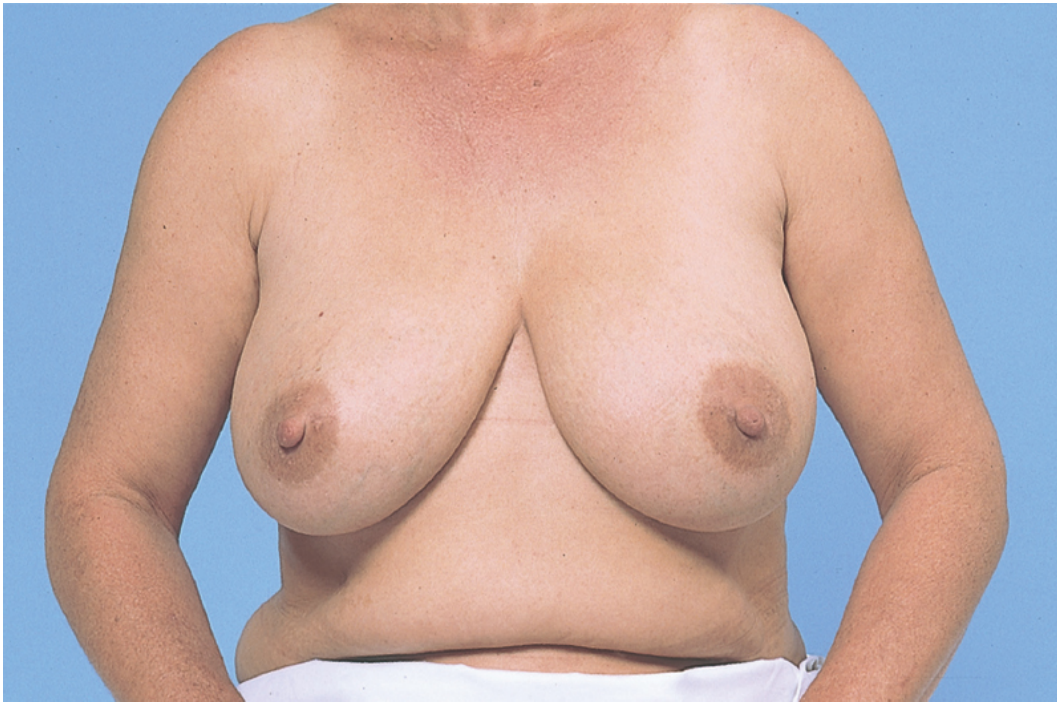

FIGURE 18-7. Inspection with arms at sides.

Female Breast

Inspection.

Inspect the breasts and nipples with the patient in the sitting position and disrobed to the waist (Fig. 18-7). A thorough examination of the breasts includes careful inspection for skin changes, symmetry, contours, and retraction in four views—arms at sides, arms over head, arms pressed against hips, and leaning forward. When examining an adolescent girl, assess

her breast development according to the Tanner sex maturity ratings (see [Chapter 25](#), Children: Infancy through Adolescence, pp. 1048–1049).

Arms at Sides. Note the clinical features listed below.

- *Appearance of the skin*, including:
 - Color
 - Skin thickness and prominence of pores, which may accompany lymphatic obstruction.
- *Size and symmetry of the breasts*. Some differences in the size of the breasts and areolae are common and usually normal.
- *Contour of the breasts*. Look for changes such as masses, dimpling, or flattening. Compare one side with the other.
- *Characteristics of the nipples*. Note size and shape, direction in which they point, any rashes or ulceration, or any discharge.

Redness suggests local infection or inflammatory carcinoma.

Thickening and prominent pores (**peau d'orange**) suggest breast cancer.

Flattening of the normally convex breast suggests cancer. See [Table 18-2](#), Visible Signs of Breast Cancer, p. 611.

Asymmetry due to change in nipple direction suggests an underlying cancer. Eczematous changes with rash, scaling, or ulceration on the nipple extending to the areola occurs in **Paget disease of the breast**, associated with underlying ductal or lobular carcinoma. (See [Table 18-2](#), Visible Signs of Breast Cancer, p. 611.)¹⁶

Occasionally, the nipple is *inverted*, or points inward, depressed below the areolar surface. It may be enveloped by folds of areolar skin, as shown in [Figure 18-8](#), but can be moved out from its sulcus. It is usually a normal variant of no clinical consequence, except for possible difficulty when breastfeeding.



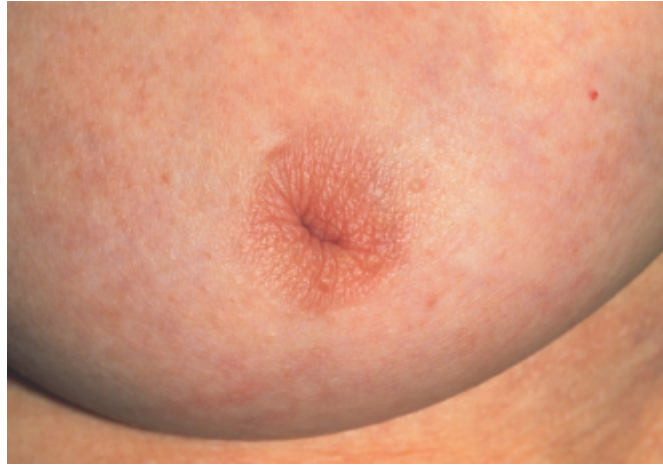

FIGURE 18-8. Inverted nipple.

A nipple pulled inward, tethered by underlying ducts signals nipple retraction from a possible underlying cancer. The retracted nipple may be depressed, flat, broad, or thickened.

Arms Over Head; Hands Pressed Against Hips; Leaning Forward. To bring out dimpling or retraction that may otherwise be invisible, ask the patient to raise her arms over her head (Fig. 18-9), then press her hands against her hips to contract the pectoral muscles (Fig. 18-10). Inspect the breast contours carefully in each position. If the breasts are large or pendulous, it may be useful to have the patient stand and lean forward (Fig. 18-11), supported by the back of the chair or the examiner's hands.

Breast dimpling or retraction in these positions suggests an underlying cancer. Cancers with fibrous strands attached to the skin and fascia over the pectoral muscles may cause inward dimpling of the skin during muscle contraction.

Occasionally, these signs accompany benign conditions such as posttraumatic fat necrosis or mammary duct ectasia but should always be further evaluated.

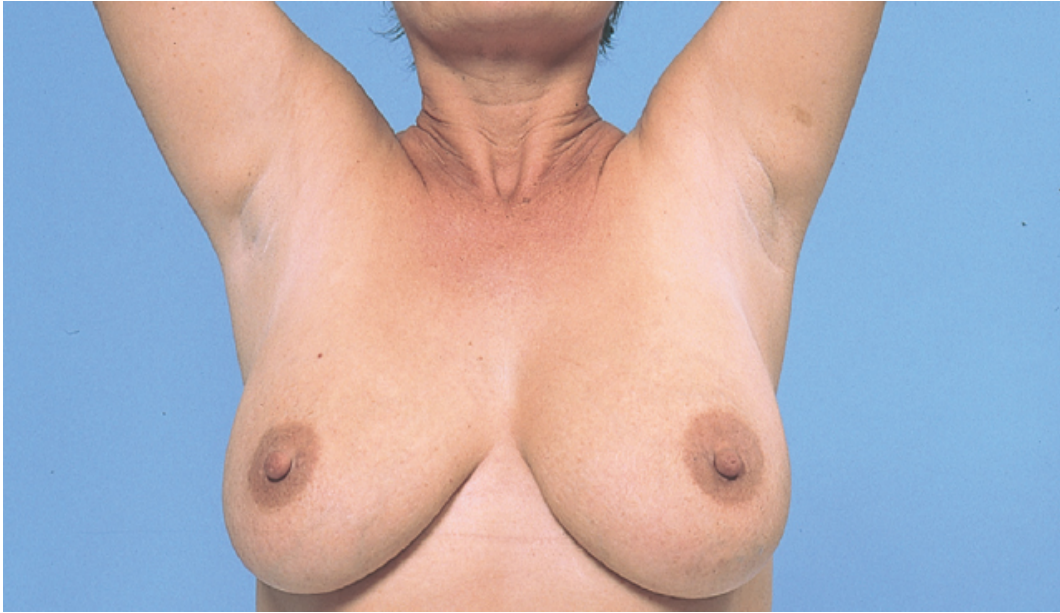

FIGURE 18-9. Inspection with arms overhead.



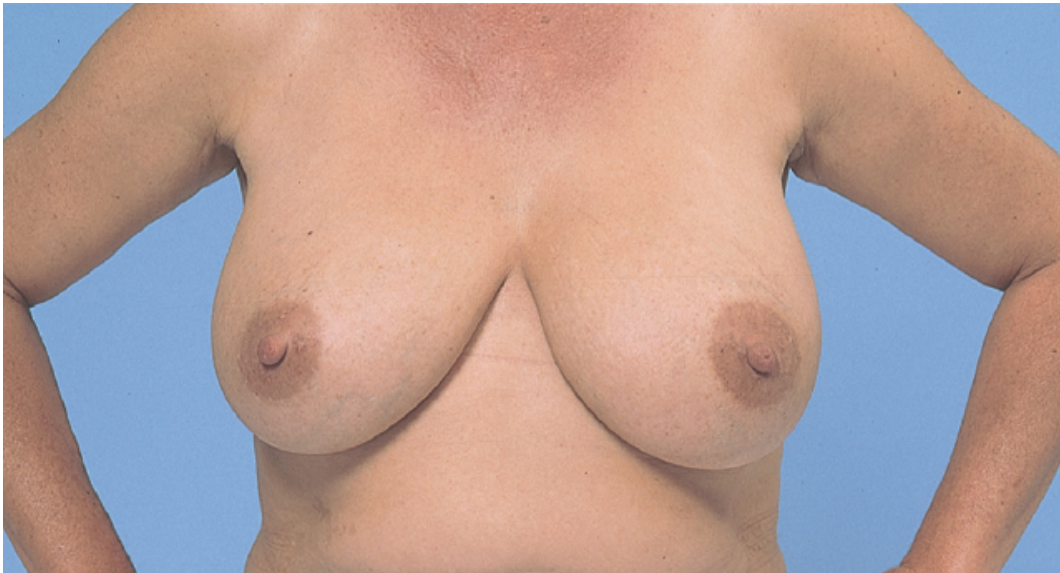

FIGURE 18-10. Inspection with hands pressed against hips.



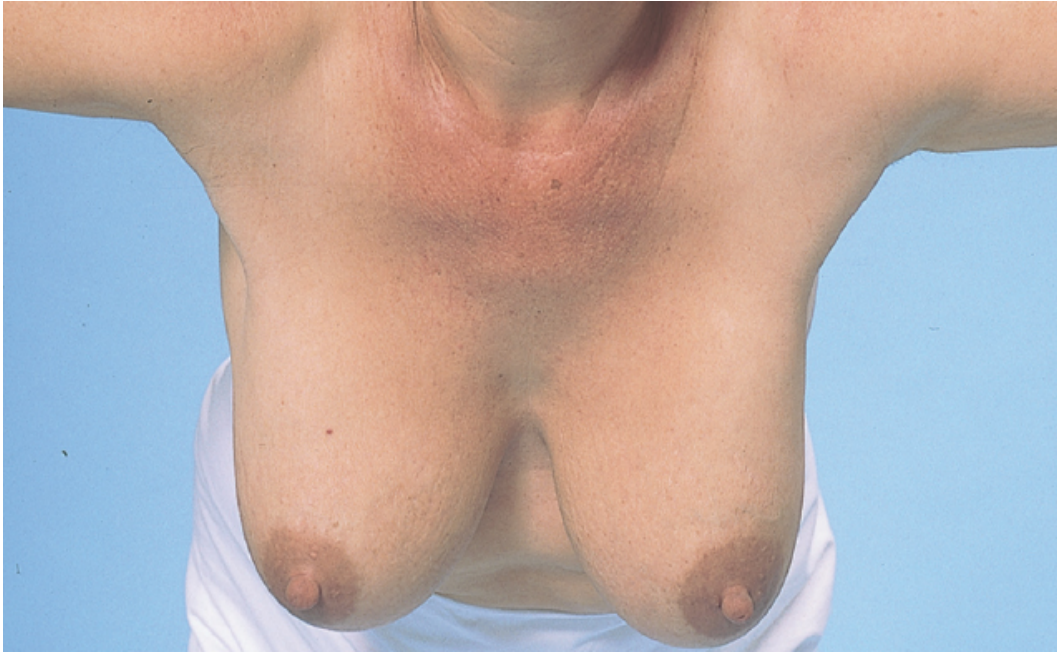

FIGURE 18-11. Inspection while leaning forward.

This position may reveal asymmetry or retraction of the breast, areola, or nipple that is not otherwise visible, suggesting an underlying cancer. (See [Table 18-2, Visible Signs of Breast Cancer](#), p. 611.)

Palpation.

Palpation is best performed with the patient supine, thus flattening the breast tissue. Palpate the rectangular area extending from the clavicle to the inframammary fold or bra line and from the midsternal line to the posterior axillary line and well into the axilla to ensure that you examine the tail of the breast.

A thorough examination takes at least 3 minutes for each breast. Use the *pads* of the second, third, and fourth fingers, keeping the fingers slightly flexed. It is important to be *systematic*. The *vertical strip pattern* shown in [Figure 18-12](#) is currently the best validated technique for detecting breast masses.¹⁵ Palpate in *small, concentric circles* applying light, medium, and deep pressure at each examining point. Press more firmly to reach the deeper tissues of a large breast. Examine the entire breast, including the periphery, tail, and axilla.

When pressing deeply on the breast, a normal rib can be mistaken for a hard breast mass.

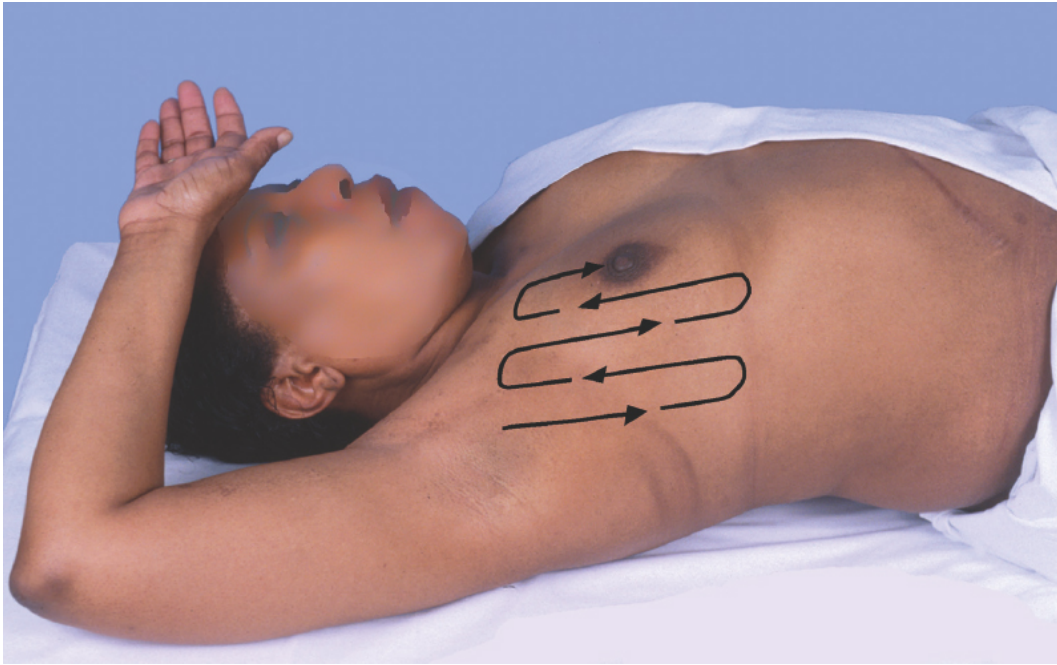

FIGURE 18-12. Vertical strip pattern, lateral breast.

Palpating the Lateral Breast. To examine *the lateral portion of the breast*, ask the patient to roll onto the opposite hip, placing her hand on her forehead but keeping the shoulders pressed against the bed or examining table. This flattens the lateral breast tissue. Begin palpation in the axilla, moving in a straight line down to the bra line, then move the fingers medially and palpate in a vertical strip up the chest to the clavicle. Continue in vertical overlapping strips until you reach the nipple, then reposition the patient to flatten the medial portion of the breast.

Nodules in the tail of the breast in the axilla (the tail of Spence) are sometimes mistaken for enlarged axillary lymph nodes.

Palpating the Medial Breast. To examine *the medial portion of the breast*, ask the patient to lie with her shoulders flat against the examining table, and then slide up her flexed elbow until it is at the level of her shoulder (Fig. 18-13). Palpate in a straight line down from the nipple to the

bra line, then back to the clavicle, continuing in vertical overlapping strips to the midsternum.

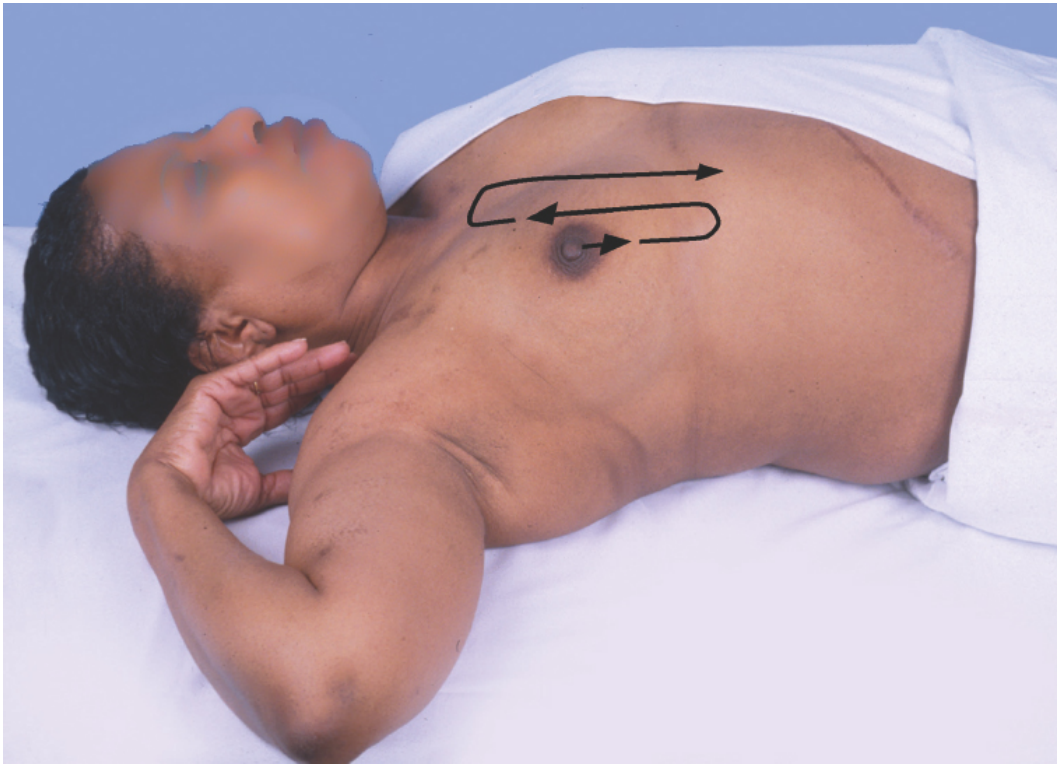

FIGURE 18-13. Vertical strip pattern, medial breast.

Examine the breast tissue carefully for:

- *Consistency of the tissues.* Normal consistency varies widely, depending on the proportions of firmer glandular tissue and soft fat. Physiologic nodularity may be present, increasing before menses. Note the firm inframammary ridge, which is the transverse ridge of compressed tissue along the lower margin of the breast, especially in large breasts. This ridge is sometimes mistaken for a tumor.
- *Tenderness* that may occur prior to menses.
- *Nodules.* Palpate carefully for any lump or mass that is qualitatively different from or larger than the rest of the breast tissue. This is sometimes called a dominant mass that may be pathologic when evaluated by mammogram, aspiration, or biopsy. Assess and describe the characteristics of any nodule:

- *Location*—by quadrant or clock, with centimeters from the nipple
- *Size*—in centimeters
- *Shape*—round or cystic, disc-like, or irregular in contour
- *Consistency*—soft, firm, or hard
- *Delimitation*—well circumscribed or not
- *Tenderness*
- *Mobility*—in relation to the skin, pectoral fascia, and chest wall. Gently move the breast near the mass and watch for dimpling. Next, try to move the nodule or mass with the patient's arm relaxed along the side of her body and then again while she presses her hand against her hip.

Tender subareolar cords suggest mammary duct ectasia, a benign but sometimes painful condition of dilated ducts with surrounding inflammation and, at times, with associated masses.

Check for cysts and inflamed areas; some cancers may be tender.

See Table 18-1, Common Breast Masses, p. 610.

Hard irregular poorly circumscribed nodules, fixed to the skin or underlying tissues, strongly suggest cancer.

A mobile mass that becomes fixed when the arm relaxes is attached to the ribs and intercostal muscles; if fixed when the hand is pressed against the hip, it is attached to the pectoral fascia.

Palpate each nipple, noting its elasticity (Fig. 18-14). Only if the patient reports nipple discharge, try to determine its origin by compressing the areola with your index finger placed in radial positions around the nipple (Fig. 18-15). Watch for discharge expressed from any of the duct openings on the nipple surface. Note the color, consistency, and quantity of any discharge and the exact location(s) where it appears.

Thickening of the nipple and loss of elasticity suggest an underlying cancer.

Milky discharge unrelated to a prior pregnancy and lactation is nonpuerperal **galactorrhea**. Causes include hyperthyroidism, pituitary prolactinoma, and dopamine antagonists, including psychotropics and phenothiazines.



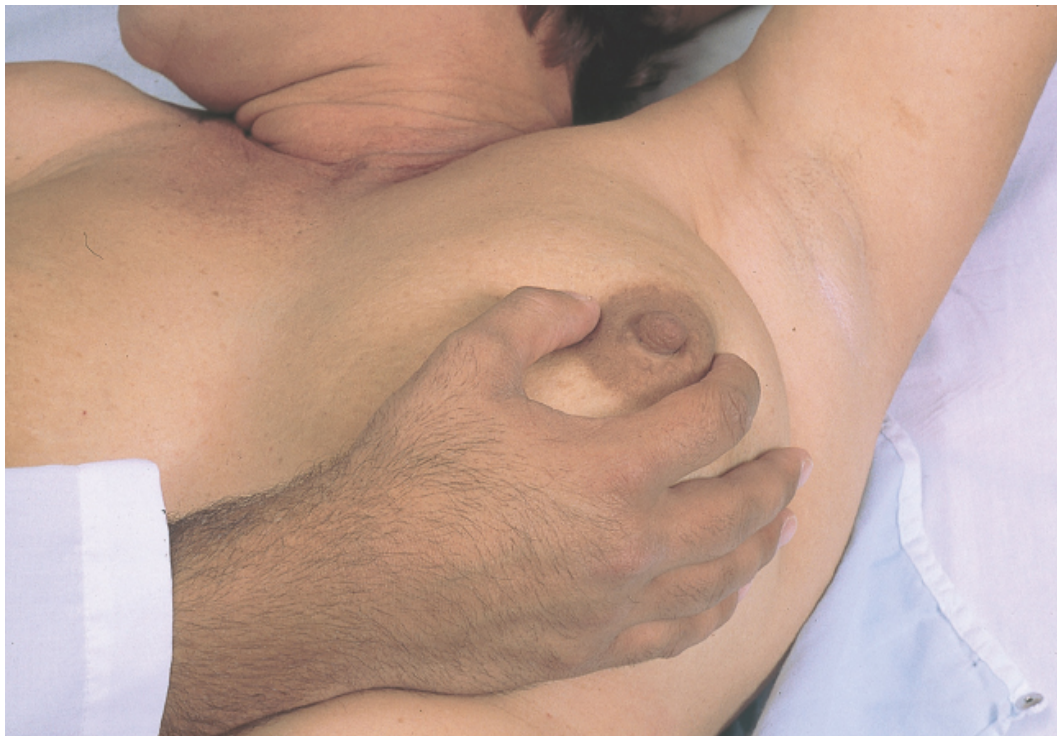

FIGURE 18-14. Palpating the nipple.



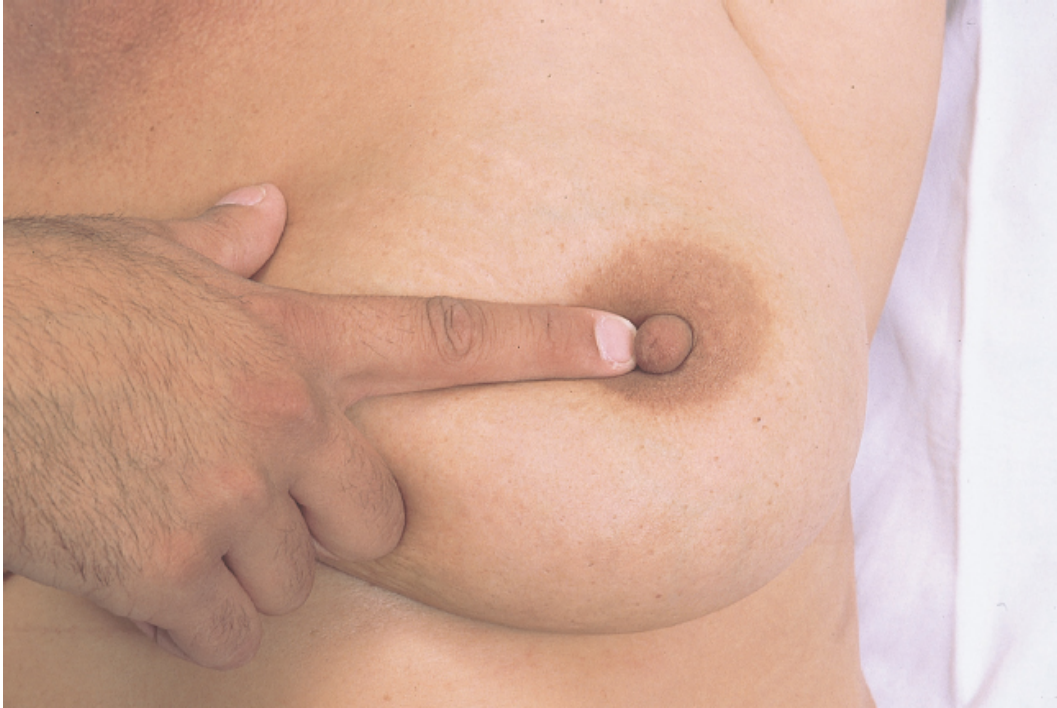

FIGURE 18-15. Compressing the areola for nipple discharge.



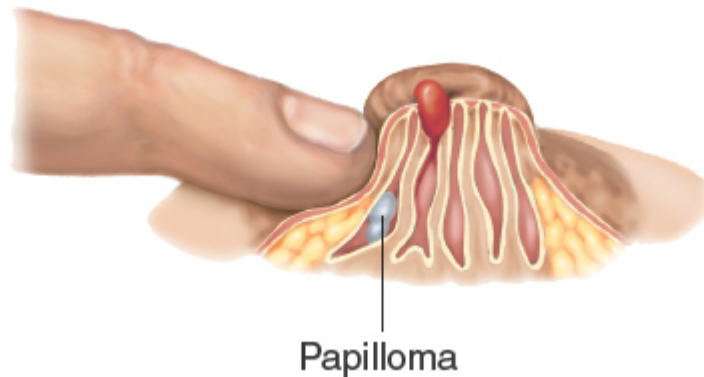

FIGURE 18-16. Intraductal papilloma.

Spontaneous unilateral bloody discharge from one or two ducts warrants further evaluation for intraductal papilloma, shown in Figure 18-16, ductal carcinoma in situ, or Paget disease of the breast. Clear, serous, green, black, or nonbloody discharges that are multiductal are usually benign.^{8,17,18}

Axillae

Although the axillae may be examined with the patient lying down, a sitting position is preferable.

Inspection.

Inspect the skin of each axilla, noting evidence of:

- Rash
- Irritation
- Infection
- Unusual pigmentation

Sweat gland infection from follicular occlusion (*hidradenitis suppurativa*) may be present.

Deeply pigmented velvety axillary skin suggests **acanthosis nigricans**—associated with diabetes; obesity; polycystic ovary syndrome; and, rarely, malignant paraneoplastic disorders.

Palpation

Left Axilla. Use your *right hand* to examine the left axilla. Ask the patient to relax with the left arm down and warn the patient that the examination may be uncomfortable. Support the patient's left wrist or hand with your left hand. Cup together the fingers of your *right hand* and reach as high as you can toward the apex of the axilla (Fig. 18-17). Place your fingers directly behind the pectoral muscles, pointing toward the midclavicle. Now press your fingers in toward the chest wall and slide them downward, trying to palpate the central nodes against the chest wall. Of the axillary nodes, the central nodes are most likely to be palpable. One or more soft, small (<1 cm), nontender nodes are frequently felt. Note their size, shape, delimitation, mobility, consistency, and any tenderness.

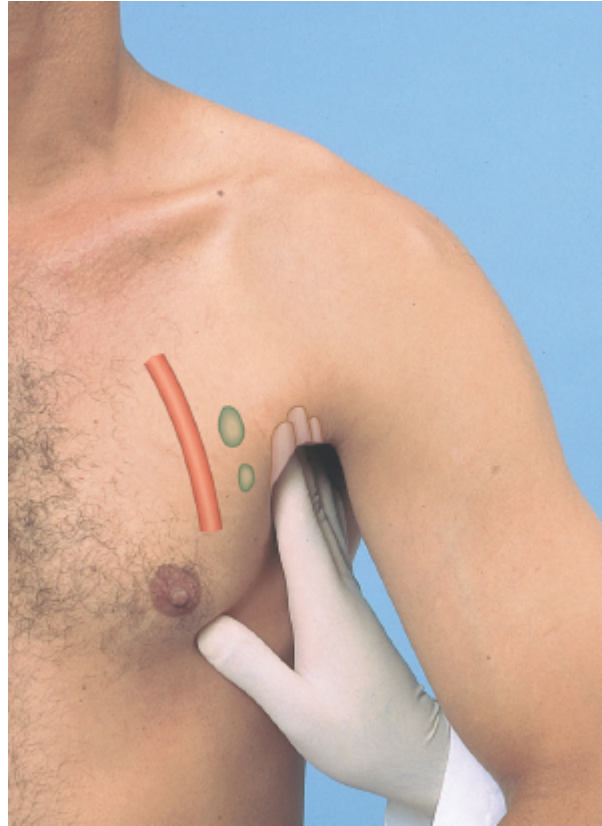

FIGURE 18-17. Palpating the left axilla.

Enlarged axillary nodes may result from infection of the hand or arm, recent immunizations or skin tests, or generalized lymphadenopathy. Check the epitrochlear nodes medial to the elbow and other groups of lymph nodes.

Right Axilla. Use your *left hand* to examine the right axilla.

Nodes that are large (≥ 1 to 2 cm) and firm or hard, matted together, or fixed to the skin or underlying tissues suggest malignancy.

If the central nodes feel large, hard, or tender, or if there is a suspicious lesion in the drainage areas for the axillary nodes, palpate for the other groups of axillary lymph nodes:

- *Anterior (pectoral) nodes*—grasp the anterior axillary fold between your thumb and fingers, and, with your fingers, palpate inside the border of the pectoral muscle.

- *Lateral (humeral or deep) nodes*—from high in the axilla, feel along the upper humerus.
- *Posterior (subscapular) nodes*—step behind the patient, and, with your fingers, feel inside the muscle of the posterior axillary fold.
- *Infraclavicular (deltopectoral) and supraclavicular nodes*—also reexamine the infraclavicular and supraclavicular nodes.

Male Breast

Examination of the male breast may be brief but is important. *Inspect the nipple and areola* for nodules, swelling, or ulceration. *Palpate the areola and breast tissue* for nodules. If the breast appears enlarged (>2 cm), distinguish between the soft fatty enlargement of obesity (*pseudogynecomastia*) and the benign firm disc of glandular enlargement (*gynecomastia*). Breast tissue in gynecomastia is often tender.

Gynecomastia arises from an imbalance of estrogens and androgens, sometimes drug related; it is not a risk factor for male breast cancer. A hard, irregular, eccentric, or ulcerating painless dominant mass suggests breast cancer.^{6,19,20}

SPECIAL TECHNIQUES

Examination after Mastectomy or Breast Reconstruction

The woman with a mastectomy warrants special care on examination.

Inspection.

Inspect the mastectomy scar and axilla carefully for any masses, unusual nodularity, or signs of inflammation or infection. Lymphedema may be present in the axilla and upper arm from lymph drainage interrupted by surgery.

Masses, nodularity, and change in color or inflammation, especially in the incision line, suggest recurrence of breast

cancer.

Palpation.

Palpate gently along the scar—these tissues may be unusually sensitive or numb. Palpate the breast tissue and incision lines bordering the breast augmentation or reconstruction areas. Use a circular motion with two or three fingers. Pay special attention to the upper outer quadrant and axilla. Note any enlarged lymph nodes.

RECORDING YOUR FINDINGS

Note that initially you may use sentences to describe your findings; later you will use phrases.

Recording the Breasts and Axillae Examination

“Breasts symmetric and smooth without nodules or masses. Nipples without discharge.” (Axillary adenopathy usually included after Neck in section on Lymph Nodes; see p. 604.)

OR

“Breasts pendulous with diffuse fibrocystic changes. Single firm 1 × 1 cm mass, mobile, and nontender, with overlying peau d’orange appearance in right breast, upper outer quadrant at 11 o’clock, 2 cm from the nipple.”

These findings suggest possible breast cancer.

HEALTH PROMOTION AND COUNSELING: EVIDENCE AND RECOMMENDATIONS

Important Topics for Health Promotion and Counseling

- Breast cancer screening

Breast Cancer in Women

Epidemiology.

Breast cancer is the most commonly diagnosed cancer in the world and the leading cause of cancer death among women.²¹ In 2015, 2.4 million women were diagnosed with breast cancer worldwide, and more than 500,000 deaths were attributed to this disease. Among women in the United States, breast cancer is the most commonly diagnosed cancer and second only to lung cancer as a cause of cancer death.²² A female born now in the United States has about a 12%, or 1 in 8, lifetime risk of developing invasive breast cancer and a 2.6%, or 1 in 38, lifetime risk of eventually dying from breast cancer.²³ About 80% of new breast cancer diagnoses occur after age 50, with a median age at diagnosis of 62.²⁴ The probability of being diagnosed with breast cancer increases with age (Box 18-1). Breast cancer mortality rates in the United States have been markedly declining since the early 1990s.

Box 18-1. Probability of Developing Invasive Female Breast Cancer by Age Intervals^{a,24}

Current Age (years)	10-Year Probability (%)
20	0.1 (1 in 1,567)
30	0.5 (1 in 220)
40	1.5 (1 in 68)
50	2.3 (1 in 43)
60	3.4 (1 in 29)
70	3.9 (1 in 25)
Lifetime Risk	12.4 (1 in 8)

^aProbability is for women who are breast cancer free at the beginning of the age interval.

The strongest risk factors for breast cancer in women are increasing age, first-degree family members diagnosed with breast cancer (especially two or more diagnosed at an early age), inherited genetic mutations, personal history

of breast cancer or ductal or lobular carcinoma in situ, biopsy-confirmed precancerous lesions, relatively denser breasts on mammography, high-dose radiation to the chest at a young age, and high levels of endogenous hormones.²⁴

A number of breast cancer risk assessment tools can be used to help women determine their personal risk of developing breast cancer (Box 18-2). This information can be used to guide decisions about when to start screening for breast cancer, how often to screen, which screening tests to perform, and whether to consider preventive interventions. One of the most commonly used tools is the National Cancer Institute's Breast Cancer Risk Assessment Tool (also known as the Gail model), which incorporates age, race/ethnicity, personal history of breast cancer or ductal or lobular carcinoma in situ, chest radiation, genetic mutations, first-degree relatives with breast cancer, previous breast biopsy results, age at menarche, and age at first delivery.²⁵

Box 18-2. Calculators for Assessing Risk of Breast Cancer

- Gail model: <http://www.cancer.gov/bcrisktool/>
- Centers for Disease Control and Prevention Division of Cancer Prevention and Control —Know BRCA Tool: <https://www.knowbrca.org/>

Prevention.

Healthy behaviors that may reduce breast cancer risk include physical activity, consuming diets high in fruits and vegetables, and limiting alcohol.²⁶ The U.S. Preventive Services Task Force (USPSTF) issued a grade B recommendation for using a risk tool to screen women for BRCA gene mutations if they have a family history of breast, ovarian, tubal, or peritoneal cancers.²⁷ BRCA gene mutations account for up to 10% of all breast cancers. Women who screen positive should be referred to genetic counselors and considered for BRCA testing. Women with BRCA mutations can consider more intensive screening strategies (see below) and prophylactic bilateral mastectomy or chemoprophylaxis to prevent breast cancer. An evidence review found that bilateral mastectomy was associated with between an 80% and 100% reduction in breast cancer incidence and mortality.²⁸ Women at high risk for breast cancer can also take selective estrogen-receptor modulators (SERMs), such as tamoxifen and raloxifene, which are used to

treat breast cancers, to reduce their risk of developing invasive breast cancer. However, taking SERMs also increases the risks of thromboembolic events and endometrial cancer. Aromatase inhibitors are another class of breast cancer treatment medications that have been shown effective for preventing breast cancer in high-risk postmenopausal women, but their use is not currently approved by the U.S. Food and Drug Administration for this indication.²⁶ The USPSTF issued a grade B recommendation encouraging clinicians to offer chemoprevention with either SERMs or aromatase inhibitors to women at increased risk for breast cancer who are also at low risk for medication complications.²⁹ National Health Interview Survey data suggest that the prevalence of chemoprevention use among eligible U.S. women is exceptionally low, perhaps due to clinician and patient concerns about side effects.³⁰

Screening.

Recommendations for breast cancer screening vary based on a women's age and risk for breast cancer. Mammography is the primary screening modality for breast cancer. Concerning findings on mammography may be further evaluated with special mammographic views, breast ultrasound, magnetic resonance imaging (MRI), or digital breast tomosynthesis (DBT). The USPSTF has summarized results of studies evaluating the potential benefits and harms of screening mammography for average-risk women (no previous breast cancer or high-risk lesion, no genetic mutation, and no history of chest radiation at a young age).^{31,32} Box 18-3 shows that the greatest mortality benefits are for women in their 60s, while women in their 40s are most likely to have false-positive results. Randomized trials also reported that screening was associated with overdiagnosis rates (finding cancers that would not otherwise be clinically detected during a women's lifetime) of 11% to 22%.

Box 18-3. Benefits and Harms of Screening Mammography by Age Ranges, Average-Risk Women

Age Group (Years)	Breast Cancer Mortality: Relative Risk (95% CI)	Deaths Prevented over 10 Yrs (95% CI) ^a	False-Positive Test Results (n) ^a	Breast Biopsies (n) ^a
40–49	0.92 (0.75–1.02)	3 (0–9)	1,212	164
50–59	0.86 (0.68–0.97)	8 (2–17)	932	159
60–69	0.67 (0.51–1.28)	21 (11–32)	808	165
70–74	0.80 (0.51–1.28)	13 (0–32)	696	175
50–69	0.78 (0.68–0.95)	13 (6–20)	—	—

^aPer 10,000 women screened for 10 yrs.

Source: Adapted from Nelson HD et al. *Ann Intern Med.* 2016;164:244–255; Nelson HD... et al. *Ann Intern Med.* 2016;164:256–267.

Based on these data, the USPSTF has issued a grade B recommendation for biennial mammography screening of women ages 50 to 74 years, a grade C recommendation (individualized decision making) for women between the ages of 40 and 49, and a grade I recommendation (insufficient evidence) for women age 75 and older.³³ They also concluded that that evidence was insufficient to evaluate the use of DBT as a screening test (grade I) as was the adjunctive use of breast ultrasound, MRI, or DBT in women with dense breasts but otherwise normal mammograms. [Box 18-4](#) shows the breast cancer screening recommendations for mammography, clinical breast examination, and breast self-examination issued by the USPSTF,³³ the American Cancer Society,³⁴ and the American College of Obstetricians and Gynecologists.³⁵ [Providers may want to perform clinical breast examinations or instruct women on performing breast self-exams when women are at very high risk for breast cancer. Breast self-examination, in combination with education efforts to address breast cancer, may also be advisable for women in limited-resource settings.](#)

Box 18-4. Recommendations for Breast Cancer Screening in Average-Risk Women

Organization	Mammography	Clinical Breast Examination	Breast Examination	Self-
U.S. Preventive Services Task Force—average-risk women	50–74 yrs—biennially <50 yrs—individualize screening based on patient specific factors ≥75 yrs—insufficient	Insufficient evidence to assess the additional benefits and harms beyond screening mammography	Recommends against teaching breast self-examination, supports breast self-awareness	

	evidence to assess the balance of benefits and harms		
American Cancer Society— average-risk women (2015)	40–45 yrs— optional annual screening 45–54 yrs—annual screening ≥55 yrs—biennial screening with option to continue annual screens Continue screening if good health and life expectancy ≥10 yrs	Not recommended	Not recommended; encourages breast self-awareness
American College of Obstetricians and Gynecologists	Offer screening starting at age 40 yrs Screening should be every 1 or 2 yrs based on a shared decision-making process Continue screening until at least age 75	May be offered in context of a shared decision-making process every 1–3 yrs for women aged 25–39 yrs and annually for women 40 yrs and older	Not recommended, but women should be counseled about breast self- awareness

Sources: Siu AL, U.S. Preventive Services Task Force. *Ann Intern Med.* 2016;164:279–296; Oeffinger KC . . . et al. *JAMA.* 2015;314:1599–1614; *Obstet Gynecol.* . . . 2017;130:241–243.

Evidence guiding screening practices for higher-risk women is limited. Experts suggest that women with moderately increased risk due to increased breast density or a family history of one or two relatives with breast cancer could reasonably consider beginning screening at an earlier age, screening annually, and screening with DBT.²⁶ Women at very high risk due to genetic mutations are recommended to undergo annual screening beginning 10 years before the youngest family member was diagnosed (though not before age 30) using mammography and MRI.³⁶ Women who received thoracic radiation are advised to begin annual screening with mammography and MRI 10 years after completing radiation, but not before age 30.

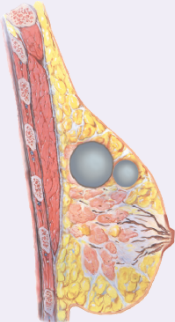
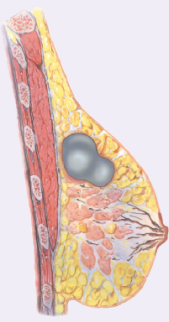
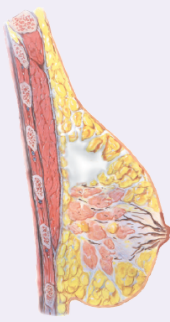
MALE BREAST CANCER

Male breast cancer accounts for less than 1% of breast cancer cases in the United States; an estimated 2,550 new cases were expected in 2018 with only 480 deaths attributed to this disease.²² Men are more likely to present at advanced stage than women because the diagnosis is often not suspected, and screening is not recommended for men. Risk factors include increasing age, radiation exposure, BRCA gene mutations, Klinefelter syndrome, testicular disorders, alcohol use, liver disease, diabetes, and obesity.

Table 18-1. Common Breast Masses

The three most common breast masses are *fibroadenoma* (a benign tumor), *cysts*, and *breast cancer*. The clinical characteristics of these masses are listed below. However, [any breast mass should be carefully evaluated and usually warrants further investigation by ultrasound, aspiration, mammography, or biopsy.](#)

The masses depicted below are large for purposes of illustration. *Fibrocystic changes*, not illustrated, are also commonly palpable as nodular, rope-like densities in women aged 25–50 yrs. They may be tender or painful. They are considered benign and not a risk factor for breast cancer.

	Fibroadenoma	Cysts	Cancer
			
Usual Age (in Years)	15–25 yrs, usually puberty and young adulthood, but up to age 55 yrs	30–50 yrs, regress after menopause except with estrogen therapy	30–90 yrs, most common over age 50 yrs
Number	Usually single, may be multiple	Single or multiple	Usually single, although may coexist with other nodules

Shape	Round, disc-like, or lobular; typically small (1–2 cm)	Round	Irregular or stellate
Consistency	May be soft, usually firm	Soft to firm, usually elastic	Firm or hard
Delimitation	Well delineated	Well delineated	Not clearly delineated from surrounding tissues
Mobility	Very mobile	Mobile	May be fixed to skin or underlying tissues
Tenderness	Usually nontender	Often tender	Usually nontender
Retraction Signs	Absent	Absent	May be present

Table 18-2. Visible Signs of Breast Cancer



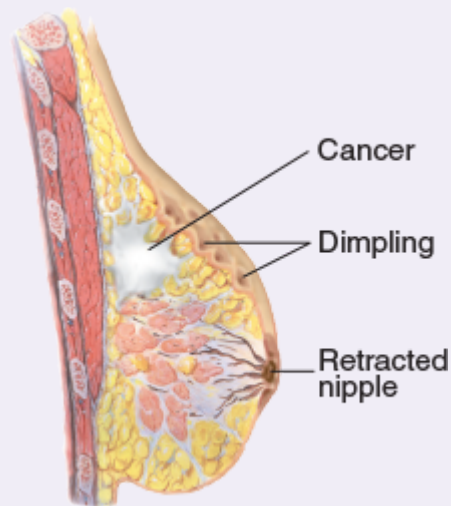

Retraction Signs

As breast cancer advances, it causes fibrosis (scar tissue). Shortening of this tissue produces *dimpling*, *changes in contour*, and *retraction or deviation of the nipple*. Other causes of retraction include fat necrosis and mammary duct ectasia.



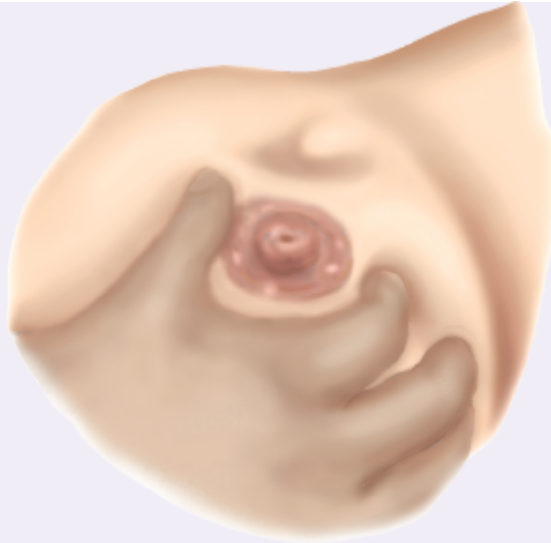

Skin Dimpling

Look for this sign with the patient's arm at rest, during special positioning, and on moving or compressing the breast, as illustrated here.



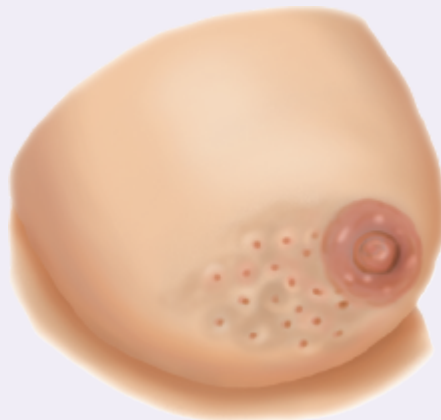

Edema of the Skin

Edema of the skin is produced by lymphatic blockade. It appears as thickened skin with enlarged pores—the so-called *peau d'orange* (orange peel) *sign*. It is often seen first in the lower portion of the breast or areola.



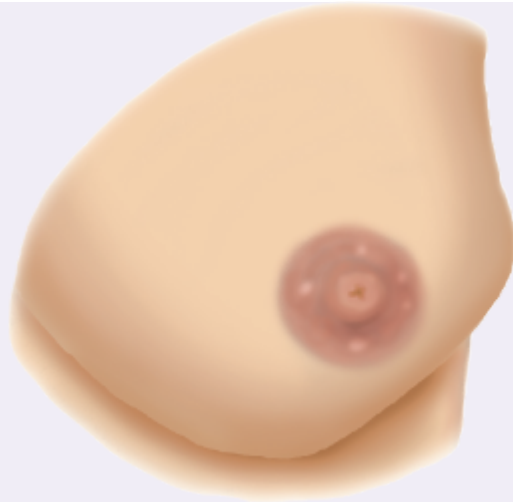

Abnormal Contours

Look for any variation in the normal convexity of each breast and compare one side with the other. Special positioning may again be useful. Shown here is marked flattening of the lower outer quadrant of the left breast.



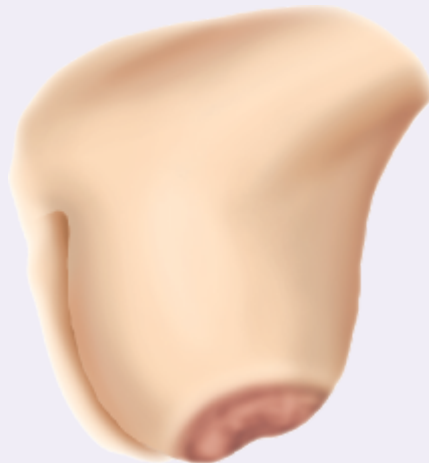

Nipple Retraction and Deviation

A retracted nipple is flattened or pulled inward, as illustrated here. It may also be broadened and feels thickened. When involvement is radially asymmetric, the nipple may deviate or point in a different direction from its normal counterpart, typically toward the underlying cancer.



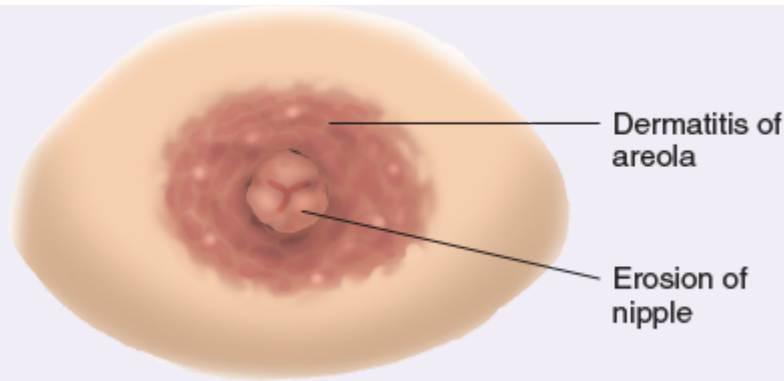

Paget Disease of the Nipple

This uncommon form of breast cancer usually starts as a scaly, eczema-like lesion on the nipple that may weep, crust, or erode. A breast mass may be present. Suspect Paget disease in any persisting dermatitis of the nipple and areola. Often (>60%) presents with an underlying in situ or invasive ductal or lobular carcinoma.

REFERENCES

1. Pandya S, Moore RG. Breast development and anatomy. *Clin Obstet Gynecol*. 2011;54(1):91–95.
2. Caouette-Laberge L, Borsuk D. Congenital anomalies of the breast. *Semin Plast Surg*. 2013;27(1):36–41.
3. Francone E, Nathan MJ, Murelli F, et al. Ectopic breast cancer: case report and review of the literature. *Aesthetic Plast Surg*. 2013;37(4):746–749.
4. Fayanju O, Margenthaler JA. Breast. In: Klingensmith ME, ed. *The Washington Manual of Surgery*. EBSCO Publishing; 2016.
5. Wai CJ. Axillary anatomy and history. *Curr Probl Cancer*. 2012;36(5):234–244.
6. Chau A, Jafarian N, Rosa M. Male breast: clinical and imaging evaluations of benign and malignant entities with histologic correlation. *Am J Med*. 2016;129(8):776–791.
7. Johnson RE, Murad MH. Gynecomastia: pathophysiology, evaluation, and management. *Mayo Clin Proc*. 2009;84(11):1010–1015.
8. Salzman B, Fleegle S, Tully AS. Common breast problems. *Am Fam Physician*. 2012;86(4):343–349.
9. Expert Panel on Breast Imaging, Moy L, Heller SL, et al. ACR appropriateness criteria palpable breast masses. *J Am Coll Radiol*. 2017;14(5S):S203–S224.
10. Expert Panel on Breast Imaging, Jokich PM, Bailey L, et al. ACR appropriateness criteria breast pain. *J Am Coll Radiol*. 2017;14(5S):S25–S33.
11. Expert Panel on Breast Imaging, Lee SJ, Trikha S, et al. ACR appropriateness criteria evaluation of nipple discharge. *J Am Coll Radiol*. 2017;14(5S):S138–S153.

12. Patel BK, Falcon S, Drukteinis J. Management of nipple discharge and the associated imaging findings. *Am J Med.* 2015;128(4):353–360.
13. Roussouw JE, Anderson GL, Prentice RL, et al. Risks and benefits of estrogen plus progestin in healthy postmenopausal women: principal results from the Women's Health Initiative randomized controlled trial. *JAMA.* 2002;288(3):321–333.
14. National Cancer Institute. Breast Cancer–Breast cancer treatment (updated April 8, 2015). Breast cancer prevention (updated February 27, 2015). Breast cancer screening (updated April 2, 2015). Available at <http://www.cancer.gov/cancertopics/types/breast>. Accessed April 25, 2018.
15. Barton MB, Elmore JG. Pointing the way to informed medical decision making: test characteristics of clinical breast examination. *J Natl Cancer Inst.* 2009;101(18):1223–1225.
16. Fenton JJ, Barton MB, Geiger AM, et al. Screening clinical breast examination: how often does it miss lethal breast cancer? *J Natl Cancer Inst Monogr.* 2005;(35):67–71.
17. American Cancer Society. *Breast Cancer Facts & Figures 2013–2014*. Atlanta, GA: American Cancer Society Inc; 2013. Available at <http://www.cancer.org/acs/groups/content/@research/documents/document/acspc-042725.pdf>. Accessed April 25, 2018.
18. National Cancer Institute. Genetics of breast and gynecologic cancers (updated April 3, 2015). Available at <http://www.cancer.gov/cancertopics/pdq/genetics/breast-and-ovarian/HealthProfessional>. Accessed April 25, 2018.
19. Key TJ. Endogenous oestrogens and breast cancer risk in premenopausal and postmenopausal women. *Steroids.* 2011;76(8):812–815.
20. Zeleniuch-Jacquotte A, Afanasyeva Y, Kaaks R, et al. Premenopausal serum androgens and breast cancer risk: a nested case-control study. *Breast Cancer Res.* 2012;14(1):R32.
21. Global Burden of Disease Cancer C, Fitzmaurice C, Allen C, et al. Global, regional, and national cancer incidence, mortality, years of life lost, years lived with disability, and disability-adjusted life-years for 32 Cancer Groups, 1990 to 2015: a systematic analysis for the global burden of disease study. *JAMA Oncol.* 2017;3(4):524–548.
22. Siegel RL, Miller KD, Jemal A. Cancer statistics, 2018. *CA Cancer J Clin.* 2018;68(1):7–30.
23. Howlader N, Noone AM, Krapcho M, et al. SEER Cancer Statistics Review, 1975–2014. Available at https://seer.cancer.gov/csr/1975_2014/.
24. American Cancer Society. Breast Cancer Facts & Figures 2017–2018. Available at: <https://www.cancer.org/content/dam/cancer-org/research/cancer-facts-and-statistics/breast-cancer-facts-and-figures/breast-cancer-facts-and-figures-2017-2018.pdf>. Accessed May 4, 2018.
25. National Cancer Institute. Breast Cancer Risk Assessment Tool. Available at <https://www.cancer.gov/bcrisktool/>. Accessed May 4, 2018.
26. Nattinger AB, Mitchell JL. Breast cancer screening and prevention. *Ann Intern Med.* 2016;164(11):ITC81–ITC96.
27. US Preventive Services Task Force, Owens DK, Davidson KW, et al. Preventive Services Task Force. Risk assessment, genetic counseling, and genetic testing for BRCA-related cancer in women: U.S. Preventive Services Task Force recommendation statement. *JAMA.* 2019;322(7):652–665.
28. Nelson HD, Smith ME, Griffin JC, et al. Use of medications to reduce risk for primary breast cancer: a systematic review for the U.S. Preventive Services Task Force. *Ann Intern Med.*

2013;158(8):604–614.

29. U.S. Preventive Services Task Force, Owens DK, Davidson KW, et al. Medications use to reduce risk of breast cancer. U.S. Preventive Services Task Force Recommendation Statement. *JAMA*. 2019;322(9):857–867.
30. Waters EA, McNeel TS, Stevens WM, et al. Use of tamoxifen and raloxifene for breast cancer chemoprevention in 2010. *Breast Cancer Res Treat*. 2012;134(2):875–880.
31. Nelson HD, Fu R, Cantor A, et al. Effectiveness of breast cancer screening: systematic review and meta-analysis to update the 2009 U.S. Preventive Services Task Force Recommendation. *Ann Intern Med*. 2016;164(4):244–255.
32. Nelson HD, Pappas M, Cantor A, et al. Harms of breast cancer screening: systematic review to update the 2009 U.S. Preventive Services Task Force Recommendation. *Ann Intern Med*. 2016;164(4):256–267.
33. Siu AL; U.S. Preventive Services Task Force. Screening for breast cancer: U.S. Preventive Services Task Force Recommendation Statement. *Ann Intern Med*. 2016;164(4):279–296.
34. Oeffinger KC, Fontham ET, Etzioni R, et al. Breast cancer screening for women at average risk: 2015 guideline update from the American Cancer Society. *JAMA*. 2015;314(15):1599–1614.
35. Practice bulletin no. 179 summary: breast cancer risk assessment and screening in average-risk women. *Obstet Gynecol*. 2017; 130(1):241–243.
36. National Comprehensive Cancer Network. NCCN Guidelines Version 1.2018. Breast cancer screening and diagnosis. Available at https://www.nccn.org/professionals/physician_gls/pdf/breast-screening.pdf. Accessed May 5, 2018.

CHAPTER 19

Abdomen

The Bates' suite offers these additional resources to enhance learning and facilitate understanding of this chapter:

- *Bates' Pocket Guide to Physical Examination and History Taking*, 9th edition
- *Bates' Visual Guide to Physical Examination* (Vol. 13: Abdomen)
- thePoint online resources, for students and instructors:
<http://thepoint.lww.com>

ANATOMY AND PHYSIOLOGY

The *abdomen* lies between the thorax and pelvis and is bordered superiorly by the inferior surface of the dome of the diaphragm (at about the fifth anterior intercostal space); posteriorly by the *lumbar vertebrae*, anterolaterally by flexible multilayered wall of muscles and sheet-like tendons (*rectus abdominis*, *transversus abdominis*, *internal* and *external oblique*); and inferiorly by the pelvic brim, which consists of the *iliac crest*, *anterior superior iliac spine*, *inguinal ligament* *pubic tubercle*, and *symphysis pubis*. Try to visualize these anatomic landmarks as shown in [Figure 19-1](#).

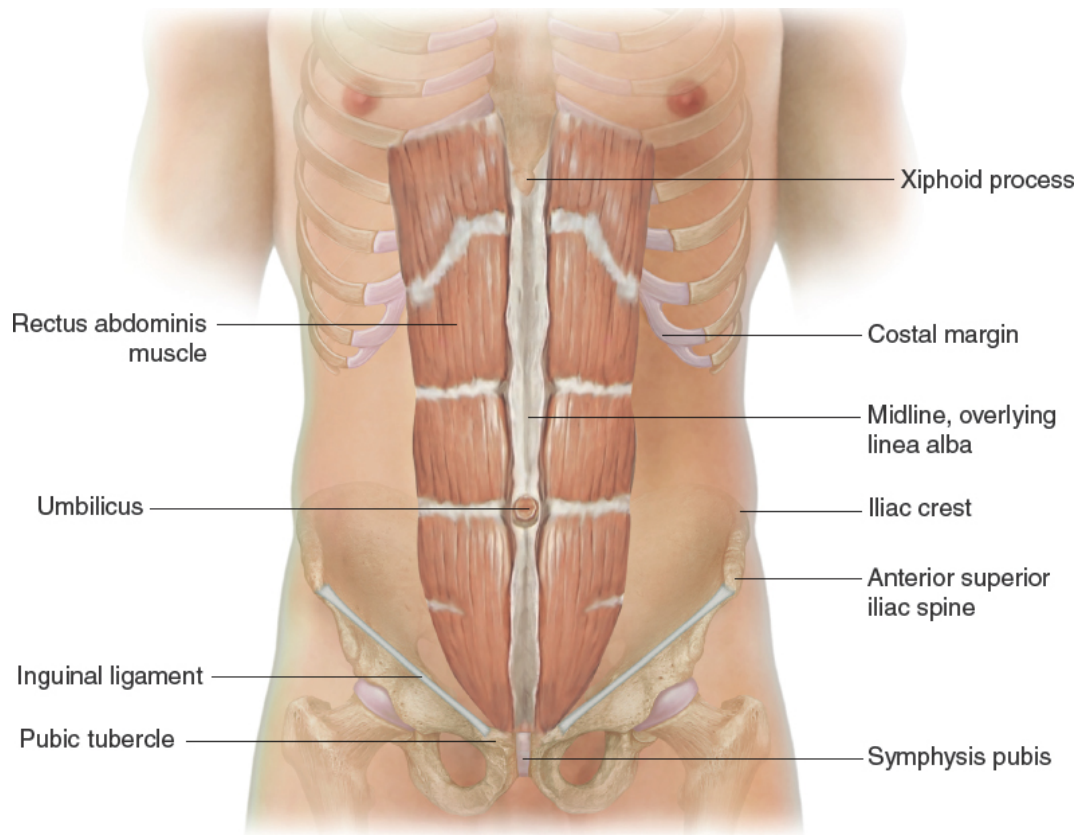

FIGURE 19-1. Landmarks of the abdomen.

The *abdominopelvic cavity* lies between the thoracic diaphragm and the pelvic diaphragm and contains two continuous cavities, the *abdominal cavity* and the *pelvic cavity*. This extended cavity houses most of the digestive organs, the spleen, and parts of the urogenital system (Fig. 19-2). Several organs are often palpable except for the stomach and much of the liver and spleen, which lie high in the abdominal cavity close to the diaphragm, where they are protected by the thoracic ribs beyond the reach of the palpating hand. Lining this cavity and folding over viscera are the *parietal* and *visceral* peritoneum.

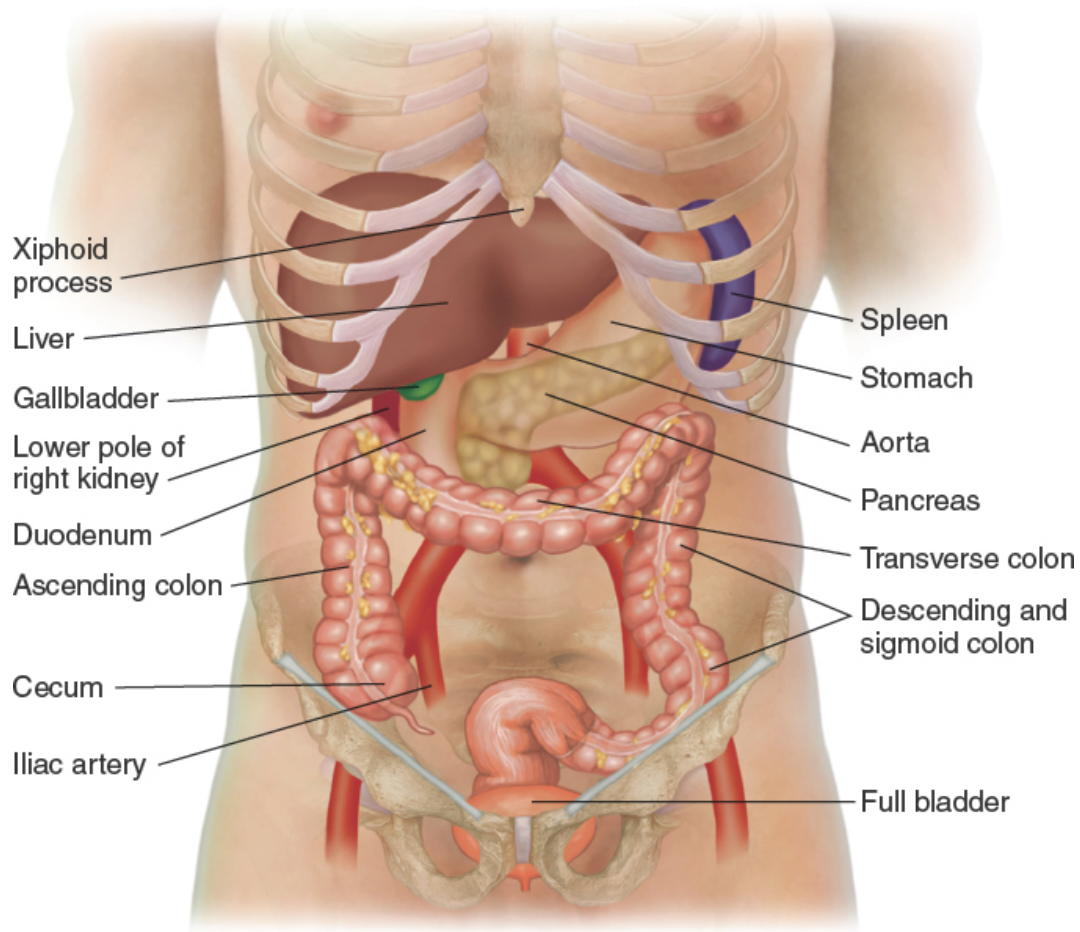

FIGURE 19-2. Abdominal viscera in situ.

Abdominal Cavity and Contents

For descriptive purposes, the abdomen is often divided by imaginary horizontal and vertical lines crossing at the umbilicus, forming the right upper, right lower, left upper, and left lower quadrants ([Fig. 19-3](#)). [Box 19-1](#) provides the anatomic structures located within each quadrant. Another system divides the abdomen into nine regions. Terms for three of them are commonly used: *epigastric*, *umbilical*, and *hypogastric* or *suprapubic* ([Fig. 19-4](#)).

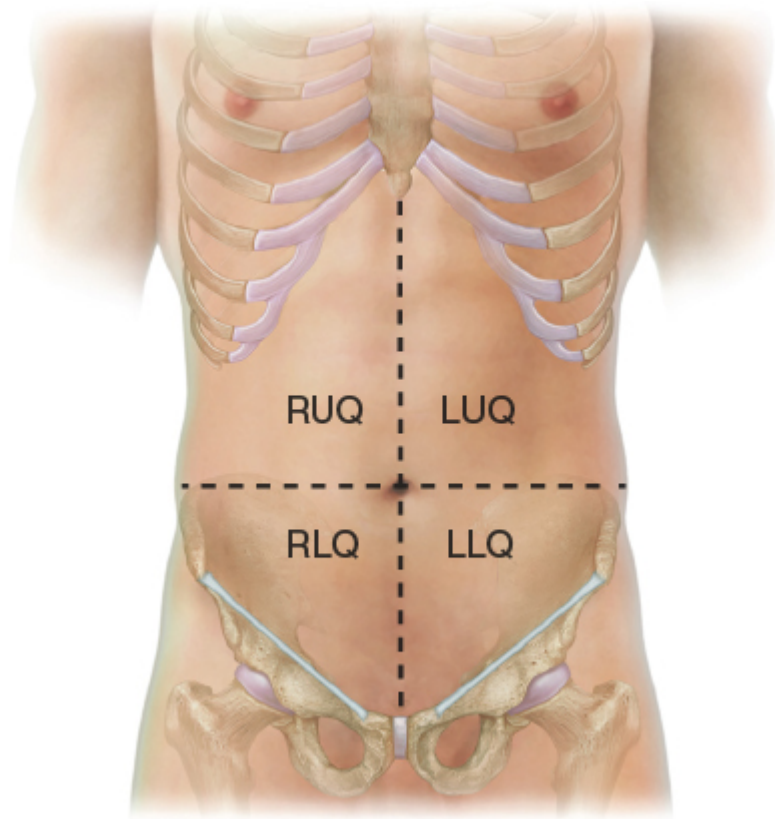

FIGURE 19-3. Quadrants of the abdomen.

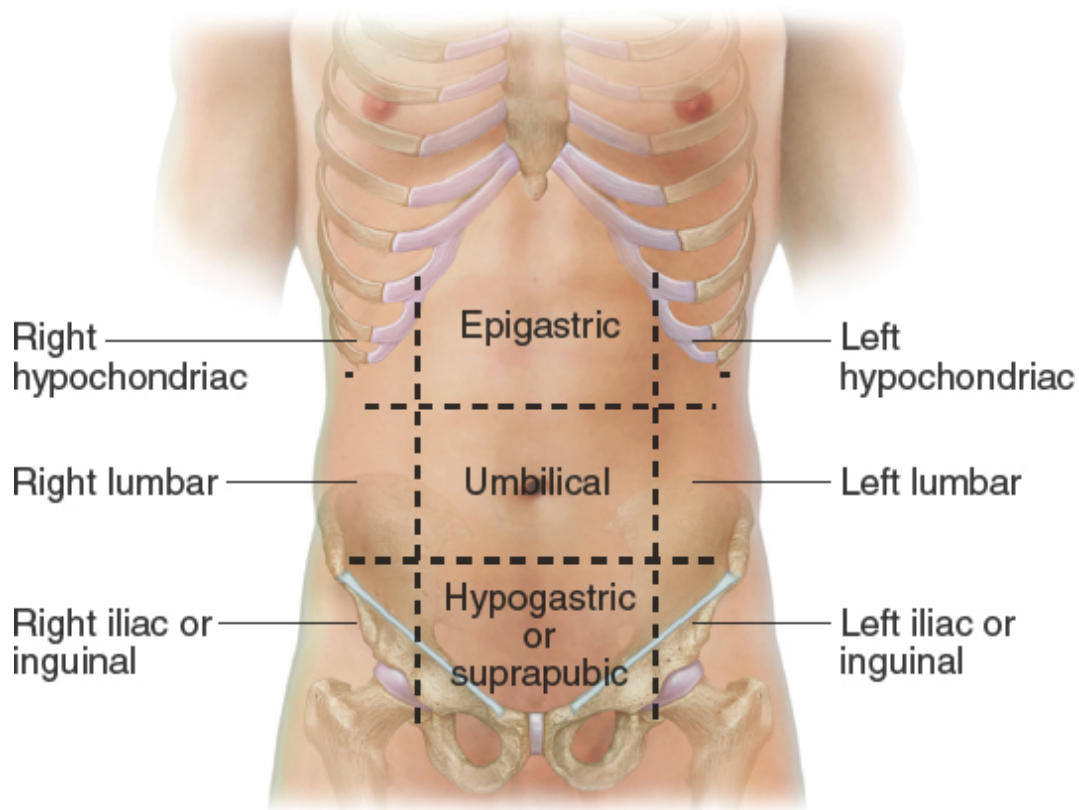

FIGURE 19-4. Regions of the abdomen.

Box 19-1. Abdominal Structures by Quadrant

Right upper quadrant (RUQ)	Liver, gallbladder, pylorus, duodenum, hepatic flexure of colon, and head of pancreas
Left upper quadrant (LUQ)	Spleen, splenic flexure of colon, stomach, and body and tail of pancreas
Left lower quadrant (LLQ)	Sigmoid colon, descending colon, and left ovary
Right lower quadrant (RLQ)	Cecum, appendix, ascending colon, terminal ileum, and right ovary

In the *right upper quadrant (RUQ)*, the soft consistency of the *liver* makes it difficult to palpate through the abdominal wall. The lower margin of the liver, the liver edge, can be palpable at the right costal margin. The *gallbladder*, which rests against the inferior surface of the liver, and the more deeply lying *duodenum* are generally not palpable unless pathologic.

Moving medially, the examiner encounters the rib cage with its *xiphoid process*, which protects the *stomach*. The *abdominal aorta* can have visible pulsations and may be palpable in the upper abdomen, or epigastrium in thin patients. At a deeper level, the lower pole of the right kidney and the tip of the 12th floating rib may be palpable, especially in children and thin individuals with relaxed abdominal muscles.

In the *left upper quadrant (LUQ)*, the *spleen* is lateral to and behind the stomach, just above the left kidney in the left midaxillary line. Its upper margin rests against the dome of the diaphragm. The 9th, 10th, and 11th ribs protect most of the spleen. The tip of the spleen may be palpable below the left costal margin in a small percentage of adults (in contrast to readily palpable splenic enlargement, or *splenomegaly*). In healthy people the *pancreas* cannot be detected.

The *left lower quadrant (LLQ)* contains the *sigmoid colon*. Portions of the distal colon (descending and sigmoid) may be palpable, especially if stool is present. In the lower midline are the *urinary bladder*, which can often be palpated when distended and in women, the *uterus* and *ovaries*.

The *appendix* is located in the right lower quadrant (RLQ) at the base of the *cecum*, the first part of the large intestine where the *terminal ileum* enters the large intestine at the *ileocecal valve*. In healthy people, these are not palpable ([Fig. 19-5](#)).

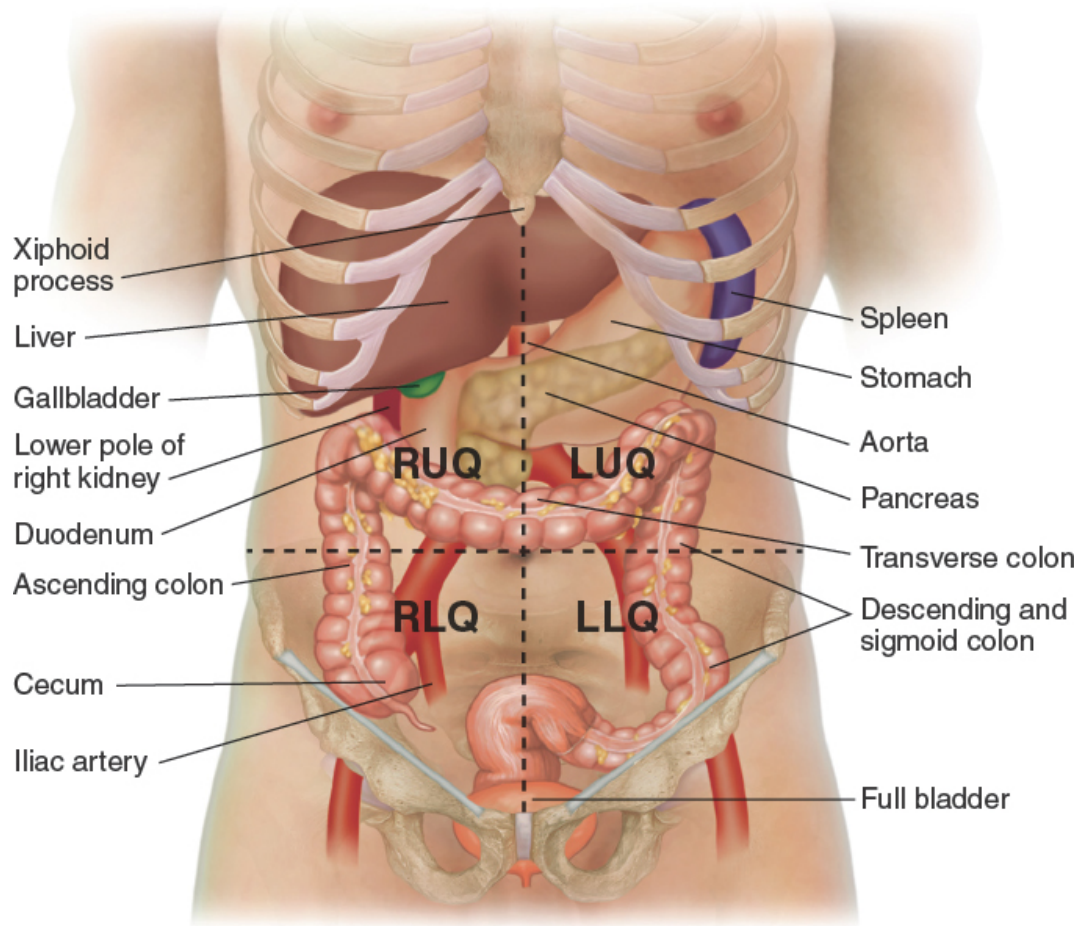

FIGURE 19-5. Abdominal quadrants and underlying structures.

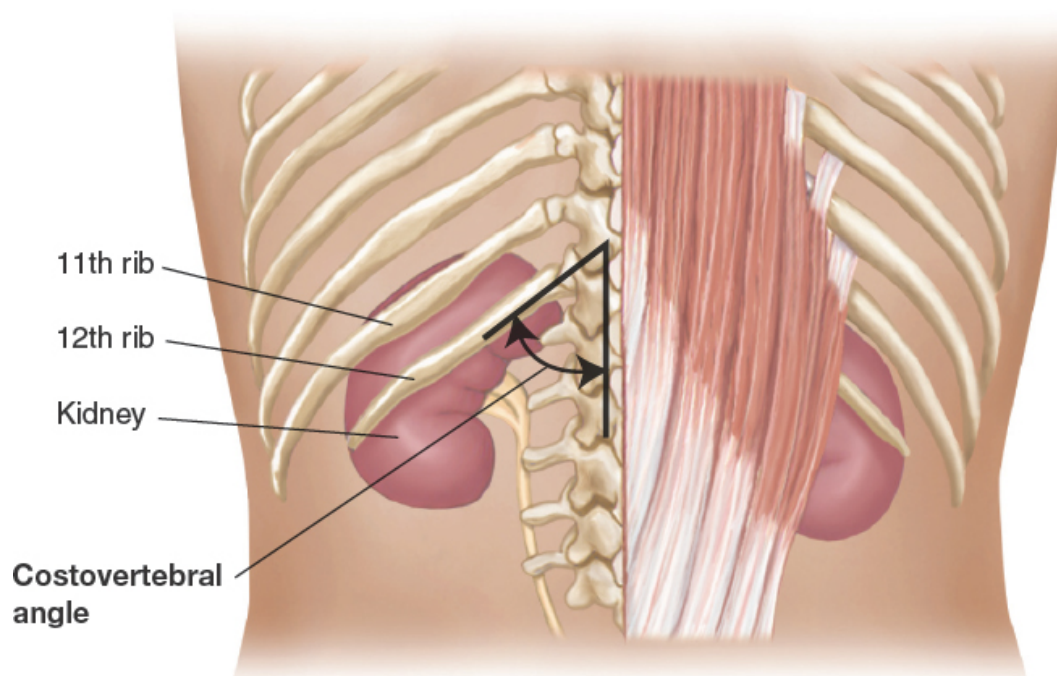

FIGURE 19-6. Kidneys and the costovertebral angle.

The *kidneys* lie posteriorly in the abdominal cavity behind the peritoneum (*retroperitoneal*). The ribs protect their upper poles (Fig. 19-6). The *costovertebral angle (CVA)*, formed by the lower border of the 12th rib and the transverse processes of the upper lumbar vertebrae, defines where to elicit for kidney tenderness, called *costovertebral angle tenderness*.

Pelvic Cavity and Contents

Continuous with the abdominal cavity, but angulated posteriorly, lies the funnel-shaped *pelvic cavity*, which contains the terminal ureters; bladder; pelvic genital organs; and, at times, loops of small and large intestine. These organs are partially protected by the surrounding pelvis.

The *urinary bladder* is a hollow reservoir with strong smooth muscle walls composed chiefly of *detrusor muscle*. It accommodates roughly 400 to 500 mL of urine filtered by the kidneys into the renal pelvis and the ureters.

Bladder expansion stimulates parasympathetic innervation at relatively low pressures, resulting in detrusor contraction and inhibition (relaxation) of the *internal urethral sphincter*, also under autonomic control. Voiding further

requires relaxation of the *external urethral sphincter*, composed of striated muscle under voluntary control. Rising pressure triggers the conscious urge to void but can be overcome by increased intraurethral pressure that prevents incontinence. Intraurethral pressure is related to smooth muscle tone in the internal urethral sphincter; the thickness of the urethral mucosa; and, in women, sufficient support to the bladder and proximal urethra from pelvic muscles and ligaments to maintain proper anatomical relationships. Striated muscle around the urethra can also contract voluntarily to interrupt voiding (Fig. 19-7).

A distended bladder may be palpable above the symphysis pubis.

Neuroregulatory control of the bladder functions at several levels. In infants, the bladder empties by reflex mechanisms in the sacral spinal cord. Voluntary control of the bladder depends on higher centers in the brain and motor and sensory pathways connecting the brain and the reflex arcs of the sacral spinal cord. When voiding is inconvenient, higher centers in the brain can inhibit detrusor contractions until the capacity of the bladder, approximately 400 to 500 mL, is exceeded. The integrity of the sacral nerves that innervate the bladder can be tested by assessing perirectal and perineal sensation in the S2, S3, and S4 dermatomes (see p. 664).

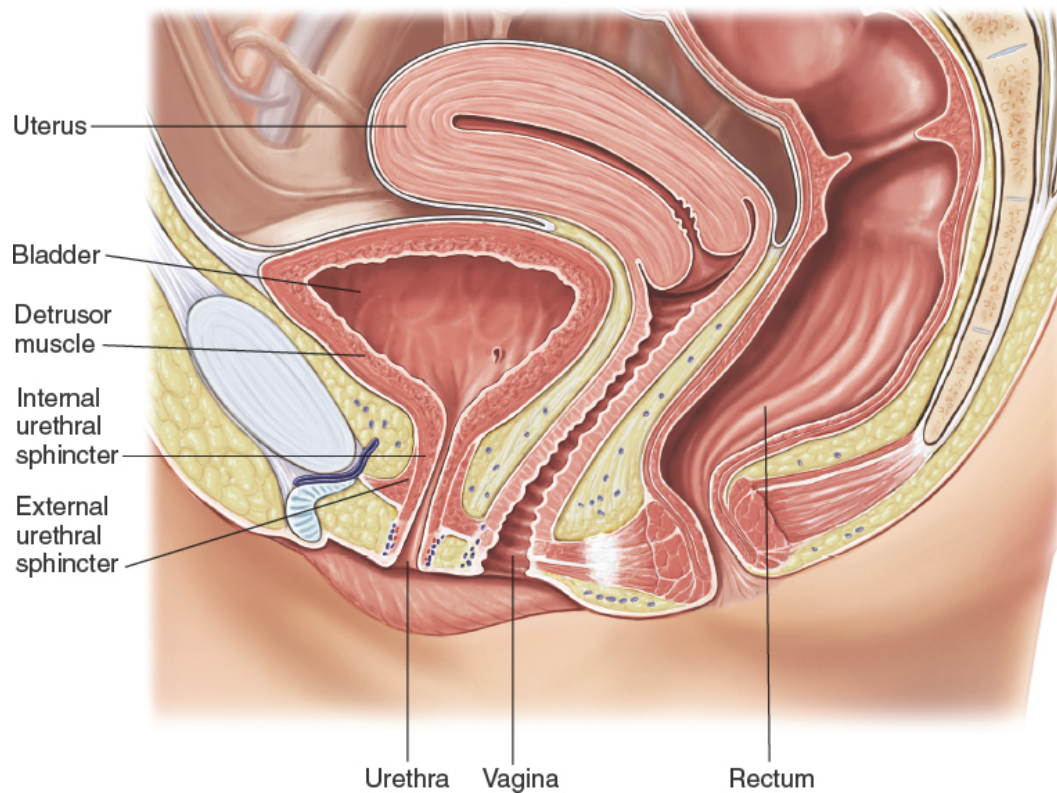

FIGURE 19-7. Female pelvic anatomy, sagittal section.

HEALTH HISTORY: GENERAL APPROACH

The interview of patients presenting with symptoms concerning the abdomen requires a systematic approach. It is often advisable to align your history taking in parallel with the structures within the abdominopelvic cavity as well as its layers. Keep the anatomical placement of the structures in the abdomen in mind to guide your questions. Ask clarifying questions to exactly know what is meant by each symptom. For example, the term “heartburn” may mean pain from reflux but may also mean angina. “Spitting up blood” may mean blood arising from the gastrointestinal (GI) tract but may also mean blood coming from the upper airways. Qualify each symptom by learning about the acuity of onset, triggering events, quality, progression, and exacerbating and relieving factors. Over time, you will be able to modify this structure-based approach and ask fewer but more focused questions that are relevant to the given presenting complaint. Remember that it takes time to become competent at this. Your skills in history taking and examination, and

clustering your findings, are important determinants of sound clinical reasoning and an astute differential diagnosis.

Common or Concerning Symptoms

Gastrointestinal Disorders

- Abdominal pain, acute and chronic
- Associated gastrointestinal symptoms including indigestion, nausea, vomiting including blood (hematemesis), loss of appetite (anorexia), early satiety
- Difficulty swallowing (dysphagia) and/or painful swallowing (odynophagia)
- Change in bowel function
- Diarrhea
- Constipation
- Jaundice

Urinary and Renal Disorders

- Urinary symptoms including suprapubic pain; dysuria, urgency, or frequency; nocturia or polyuria; urinary incontinence; hematuria
- Flank pain and ureteral colic

GI complaints rank high among reasons for office and emergency room visits. You will encounter a wide variety of upper GI symptoms, including abdominal pain, reflux, nausea and vomiting with or without blood, difficulty or pain with swallowing, loss of appetite, and jaundice. Abdominal pain (including cramps and spasms) accounted for more than 15 million outpatient visits and 12 million emergency room visits in 2015.^{1,2} Lower GI complaints are also common: pain; diarrhea; constipation; change in bowel habits; and blood in the stool, which can be further classified as bright red blood or dark and tarry (*melena*).

Numerous symptoms also originate in the genitourinary (GU) tract: difficulty initiating urination, urgency and frequency, hesitancy and decreased stream in men, high urine volume, frequent urination at night (*nocturia*), incontinence, blood in the urine (*hematuria*), and flank pain and colic from renal stones or infection. These are often accompanied by GI symptoms such as abdominal pain, nausea, and vomiting.

Abdominal Pain

The history of present illness is arguably the most important part of the interview for the patient presenting with abdominal pain. Attempt to clarify the presenting symptoms carefully and obtain clues from accompanying

symptoms as described in [Box 19-2](#).³ A careful history alone can lead to the correct diagnosis in 76% of cases.⁴

Box 19-2. Key Information to Obtain in the Medical Interview of a Patient with Abdominal Pain

- **Onset:** The timing as to when the patient's symptoms occurred and its progression can help determine the likelihood of an emergent cause.
- **Location:** The knowledge of where the viscera are positioned in the abdominal cavity is a key part in narrowing the differential diagnosis to the potential affected organs. (See [Fig. 19-5](#).)
- **Character:** Determining the underlying pathophysiologic process of the patient's pain (*visceral* or *somatic*) may help in elucidating the cause. (See [Table 19-1](#).)
- **Radiation:** Presence or absence of pain migration can help determine the cause, especially in disease processes involving the liver, biliary tract, and appendix.
- **Palliative, Provoking, or Associated Factors:** These may provide insight into the differential diagnosis. Examples include relief of pain by vomiting, increased pain with eating, anorexia, fever, diarrhea, and constipation.
- **Past Medical, Surgical, and Social History:** These can help provide clues to possible causes. Examples include prior similar pain episodes in the past; presence of comorbid conditions, such as diabetes or atrial fibrillation; medication use (e.g., nonsteroidal anti-inflammatory drugs [NSAIDs]), history of previous abdominal surgery; smoking and illicit drug use; history of sexually transmitted infections (STIs); and infertility.

Before exploring common symptoms, review the mechanisms and clinical patterns of abdominal pain. There are three broad categories of abdominal pain:

See [Table 19-1, Abdominal Pain](#), pp. 654–657.

- *Visceral* pain occurs when hollow abdominal organs such as the intestine or biliary tree contract unusually forcefully or are distended or stretched ([Fig. 19-8](#)). Solid organs such as the liver can also become painful when their capsules are stretched. **Visceral pain is typically nonspecific and difficult to localize.** It is typically palpable near the midline at levels that vary according to the structure involved, as illustrated in [Figure 19-8](#). Ischemia also stimulates visceral pain fibers. Visceral pain varies in quality and may be gnawing, cramping, or aching. As the pain progresses, systemic symptoms such as sweating, pallor, nausea, vomiting, and restlessness may follow.

Visceral pain in the RUQ suggests liver distention against its capsule from the various causes of hepatitis, including alcoholic hepatitis or biliary pathology.

Visceral periumbilical pain can be suggestive of early acute appendicitis from distention of an inflamed appendix. It gradually changes to parietal pain in the RLQ from inflammation of the adjacent parietal peritoneum.

For pain disproportionate to physical findings, suspect intestinal mesenteric ischemia.

- *Somatic or parietal* pain originates from inflammation of the parietal peritoneum, called *peritonitis*, which can be localized or diffuse. It is a steady, aching pain that is usually more severe than visceral pain and more precisely localized over the involved structure. It is typically aggravated by movement or coughing. Patients with parietal pain usually prefer to lie still.

In contrast to peritonitis, patients with colicky pain from a renal stone move around frequently trying to find a comfortable position.

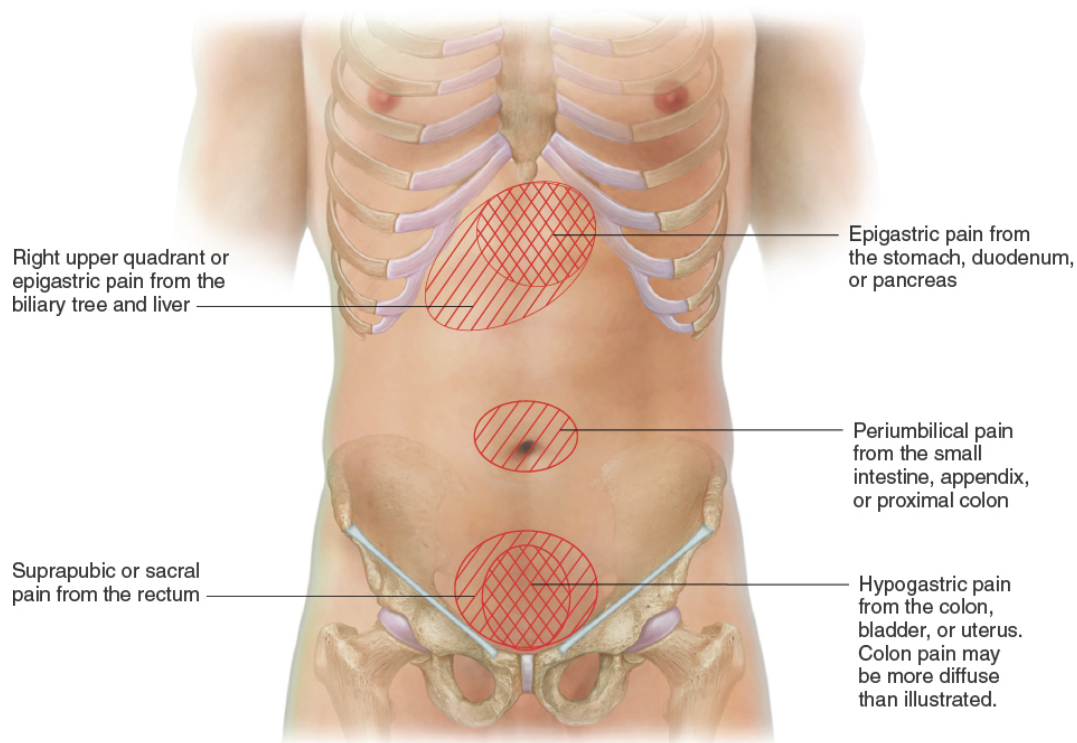

FIGURE 19-8. Areas of manifestation of visceral pain from abdominal viscera.

- *Referred* pain is felt in more distant sites that are innervated at approximately the same spinal levels as the disordered structures. Referred pain often develops as the initial pain becomes more intense and seems to radiate or travel from the initial site. Palpation at the site of referred pain often does not result in tenderness.

Pain of duodenal or pancreatic origin may be referred to the back, pain from the biliary tree, to the right scapular region or the right posterior thorax.³

Pain from pleurisy or inferior wall myocardial infarction may be referred to the epigastric area.

Pain may also be referred to the abdomen from the chest, spine, or pelvis, further complicating the assessment of abdominal pain.

Upper Abdominal Pain, Discomfort, and Heartburn. The prevalence of recurrent upper abdominal discomfort or pain is approximately 25% in the United States and other developed countries.⁴ In recent years, consensus

statements from expert societies have clarified the definitions and classification of numerous abdominal symptoms, particularly the 2016 Rome IV criteria for functional GI disorders.⁵ Understanding carefully defined terminology will help you identify the patient's underlying condition. *Discomfort* is defined as a subjective negative feeling that is nonpainful. It can include various symptoms such as bloating, nausea, upper abdominal fullness, and heartburn.

Studies suggest that neuropeptides such as 5-hydroxytryptophan and substance P mediate interconnected symptoms of pain, bowel dysfunction, and stress.⁶

Acute Upper Abdominal Pain or Discomfort. For patients with abdominal pain, causes range from benign to life threatening, so take the time to conduct a careful history.

- First determine how the pain started. Was there an inciting event? Then establish the timing of the pain. Is it acute or chronic? Acute abdominal pain has many patterns. Did the pain start suddenly or gradually? When did it begin? How long does it last? What is its pattern over a 24-hour period? Over weeks or months? Is the illness acute, or chronic and recurring?

In emergency rooms, 40% to 45% of patients have nonspecific pain, but 15% to 30% need surgery, usually for appendicitis, intestinal obstruction, or cholecystitis.⁸

- Ask patients to *describe the pain in their own words*. Pursue important details: “Where does the pain start?” “Does it radiate or travel anywhere?” “What is the pain like?” Only if the patient has trouble describing the pain, you should try offering several choices: “Is it sharp or dull, constant or intermittent?” “Has the pain traveled or changed in nature since the onset?”
- **Then ask the patient to *point to the pain*.** Patients cannot always clearly describe the location of pain in words. The quadrant where the pain is located helps identify the underlying organs that may be involved. If clothes interfere, repeat the question during the physical examination.

Epigastric pain can occur with gastroesophageal reflux disease (GERD), pancreatitis, and perforated duodenal ulcers.

RUQ pain is associated with pathology with the biliary tree and the liver.

- Ask the patient to rank the *severity of the pain* on a scale of 1 to 10. Note that severity does not always help identify the cause. Sensitivity to abdominal pain varies widely and tends to diminish in older adults, masking acute abdominal conditions. Individual differences in pain thresholds and accommodation to pain during daily activities also affect ratings of severity.
- As you explore *factors that aggravate or relieve the pain*, pay special attention to body position, association with meals, alcohol, medications (including aspirin, NSAIDs, and any over-the-counter medications), stress, and use of antacids. Ask if indigestion or discomfort is related to exertion and relieved by rest.

Note that angina from inferior wall coronary artery disease may present as “indigestion,” but is precipitated by exertion and relieved by rest. See Table 15-3, Chest Pain, pp. 478–479.

Chronic Upper Abdominal Discomfort or Pain. *Dyspepsia* is defined as chronic or recurrent discomfort or pain centered in the upper abdomen, characterized by epigastric pain or burning (or both) and postprandial fullness or early satiety (or both).^{5,7} Note that bloating, nausea, or belching can occur alone but also can accompany other disorders. If these conditions occur alone, they do not meet the criteria for dyspepsia.

Bloating may occur with a spectrum of disorders ranging from benign to more concerning, such as lactose intolerance, irritable bowel syndrome (IBS), inflammatory bowel disease (IBD), and GERD, to early presentation of malignancies.

Many patients with upper abdominal discomfort or pain will have *functional*, or *non-ulcer, dyspepsia*, defined as a 3-month history of nonspecific upper abdominal discomfort or nausea not attributable to structural abnormalities or peptic ulcer disease (PUD). Symptoms are usually recurring and present for more than 6 months.³

Multifactorial causes include delayed gastric emptying (20% to 40%), PUD with or without *Helicobacter pylori* (20% to 60%), PUD (up to 15% if *H. pylori* is present), IBS, and psychosocial factors.⁵

Many patients with chronic upper abdominal discomfort or pain complain of heartburn, dysphagia, or effortless regurgitation.

If patients report heartburn and effortless regurgitation together more than once a week, the accuracy of diagnosing GERD is over 90%.^{5,9,10}

These symptoms or mucosal damage on endoscopy are the diagnostic criteria for GERD. Risk factors include reduced salivary flow, which increases mucosal acid exposure by dampening the actions of the bicarbonate buffer; obesity; delayed gastric emptying; selected medications; hiatal hernia and increased intraabdominal pressure.

Heartburn is a rising retrosternal burning pain or discomfort occurring weekly or more often. It is typically aggravated by foods such as alcohol; chocolate; citrus fruits; coffee; onions; and peppermint; or positions like bending over, exercising, lifting, or lying supine.

Angina from inferior wall coronary ischemia along the diaphragm may also present as heartburn. See Table 15-3, Chest Pain, pp. 478–479.

Some patients with GERD have atypical respiratory symptoms such as chest pain, cough, wheezing, and aspiration pneumonia. Others complain of pharyngeal symptoms, such as hoarseness chronic sore throat, and laryngitis.¹⁰

A total of 30% to 90% of patients with asthma and 10% with specialty referral for throat conditions have GERD-like symptoms.

- Some patients may have “alarm symptoms,” such as
 - Difficulty swallowing (*dysphagia*)

- Pain with swallowing (*odynophagia*)
- Recurrent vomiting
- Evidence of GI bleeding
- Early satiety
- Weight loss
- Anemia
- Risk factors for gastric cancer
- Palpable mass
- Painless jaundice

Patients who have uncomplicated GERD who fail empiric therapy, age >55 years, and “alarm symptoms” warrant endoscopy to evaluate possible esophagitis, peptic strictures, Barrett esophagus, or esophageal cancer.

Of those with suspected GERD, ~50% to 85% have no disease on endoscopy.^{14,15}

Approximately 10% of patients with chronic longstanding heartburn have *Barrett esophagus*, a metaplastic change in the esophageal lining from normal squamous to columnar epithelium. In those affected, dysplasia on endoscopy increases the risk of esophageal cancer from 0.1% to 0.5% (no dysplasia) to 6% to 19% per patient year (high-grade dysplasia).¹⁴

Lower Abdominal Pain and Discomfort. Lower abdominal pain and discomfort may be acute or chronic. Asking the patient to point to the pain and characterize all its features, combined with findings on the physical examination, is key to identifying possible causes. Some acute pain, especially in the suprapubic area or radiating from the flank, may originate in the GU tract (see p. 630).

Acute Lower Abdominal Pain. Patients may complain of acute pain localized to the RLQ. Find out if it is sharp and continuous, or intermittent and cramping, causing them to double over.

RLQ pain or pain that migrates from the periumbilical region, combined with nausea, vomiting, and loss of appetite is suspicious for *appendicitis*. In women, consider pelvic

inflammatory disease (PID), ruptured ovarian follicle, and ectopic pregnancy.

Combining clinical examination findings with laboratory inflammatory markers and imaging (CT scan, ultrasound) markedly reduces misdiagnosis and unnecessary surgery.^{11–14}

Cramping pain radiating to the flank or groin accompanied by urinary symptoms may be suggestive of *nephrolithiasis* (renal stone).

When patients report acute pain in the LLQ or diffuse abdominal pain, investigate associated symptoms such as fever and loss of appetite.

Pain in the LLQ accompanied by diarrhea in a patient with a history of constipation is suggestive of *diverticulitis*. Nonspecific diffuse abdominal pain with abdominal distention, nausea, emesis, and lack of flatus and/or bowel movements is symptomatic of a *bowel obstruction* (see pp. 626–627).

Patients who have peritonitis require surgical evaluation urgently. *Peritonitis* is marked by severe diffuse abdominal pain with guarding and rigidity on examination. Patients may or may not have accompanying abdominal **distention**.

Chronic Lower Abdominal Pain. If there is *chronic pain* in the quadrants of the lower abdomen, ask about change in bowel habits and alternating diarrhea and constipation.

Change in bowel habits with a palpable mass warns of late-stage colon cancer.

Diagnostic criteria for IBS is a diagnosis of exclusion and requires intermittent pain for 12 weeks of the preceding 12 months with relief from defecation, change in frequency of bowel movements, or change in form of stool (loose, watery, pellet-like), linked to luminal and mucosal irritants that alter motility, secretion, and pain sensitivity.¹⁵

Abdominal Pain and Associated Gastrointestinal Symptoms

Patients often experience abdominal pain in conjunction with other symptoms. Begin by asking “How is your appetite?” then pursue symptoms such as *indigestion*, *nausea*, *vomiting*, and *anorexia*.

Indigestion. *Indigestion* is a general term for distress associated with eating that can have many meanings. Urge your patient to be more specific.

Anorexia, nausea, and vomiting accompany many disorders ranging from benign to more insidious, including pregnancy, diabetic ketoacidosis, adrenal insufficiency, hypercalcemia, uremia, liver disease, emotional states, and adverse drug reactions. Induced vomiting without nausea is more indicative of bulimia.

Nausea and Vomiting. *Nausea*, often described as “feeling sick to my stomach,” may progress to retching and vomiting. *Retching* describes involuntary spasm of the stomach, diaphragm, and esophagus that precedes and culminates in *vomiting*, the forceful expulsion of gastric contents out of the mouth.

Some patients may not actually vomit but raise esophageal or gastric contents without nausea or retching, called *regurgitation*.

Regurgitation is a common symptom of GERD; however, it can also be a presenting symptom of esophageal stricture, Zenker diverticulum, or esophageal or gastric malignancy.

Ask about any vomitus or regurgitated material and inspect it if possible, noting the color, odor, and quantity. Help the patient to specify the amount: a teaspoon? Two teaspoons? A cupful?

Vomiting and nausea with constipation or **obstipation** (severe constipation with inability to pass both stool and gas) is indicative of a bowel obstruction and warrants further imaging workup.

Patients with symptoms and abdominal pain and tenderness may have ischemia, which requires urgent cross-sectional imaging and surgical consultation.

Hematemesis. Ask specifically if the vomitus contains any blood and quantify the amount. Gastric juice is clear and mucoid. Small amounts of yellowish or greenish bile are common and have no special significance. Brownish or blackish vomitus with a “coffee grounds” appearance suggests blood altered by gastric acid. Bloody emesis is called *hematemesis*.

Hematemesis may accompany esophageal or gastric varices, Mallory–Weiss tears, or PUD.

Is there any dehydration from prolonged vomiting or significant blood loss? Do the patient’s symptoms suggest any complications of vomiting, such as aspiration into the lungs, seen in debilitated, obtunded, or elderly patients?

Symptoms of blood loss such as lightheadedness or syncope depend on the rate and volume of bleeding and are rare until blood loss exceeds 500 mL.

Anorexia. *Anorexia* is loss or lack of appetite. Find out if it arises from intolerance to certain foods, fear of abdominal discomfort (or “*food fear*”), or distortions in self-image. Check for associated nausea and vomiting.

See Chapter 8, General Survey, Vital Signs, and Pain, p. 213.

Early Satiety. Patients may complain of unpleasant abdominal fullness after light or moderate meals, or early satiety, the inability to eat a full meal. A dietary assessment or recall may be warranted.

If fullness or early satiety, consider diabetic gastroparesis, anticholinergic medications, gastric outlet obstruction, and gastric cancer.

Difficulty Swallowing (Dysphagia) and/or Painful Swallowing (Odynophagia)

Less commonly, patients may report difficulty swallowing from impaired passage of solid foods or liquids from the mouth to the stomach, or **dysphagia**. Food seems to stick or “not go down right,” suggesting motility disorders or structural anomalies. The sensation of a lump or foreign body in the throat at rest that improves or disappears with swallowing, called a *globus sensation*, is not true dysphagia.

Xerostomia (insufficient saliva) commonly present in older adult men and women ≥ 70 years can give rise to the sensation of difficulty swallowing food. For types of dysphagia, see [Table 19-2, Dysphagia](#), p. 658.

Indicators of oropharyngeal dysphagia include delay in initiating swallowing, postnasal regurgitation or coughing from aspiration, and repetitive swallowing to achieve clearance. Causes may be *neurologic* like stroke, Parkinson disease, or amyotrophic lateral sclerosis; *muscular* like muscular dystrophy or myasthenia gravis; or *structural* as seen in esophageal stricture and hypopharyngeal diverticuli (Zenker diverticulum). Causes are generally structural in younger adults and neurologic/muscular in older adults.¹⁶

Ask the patient to point to where the dysphagia occurs.

Pointing to below the sternoclavicular notch suggests esophageal dysphagia.

Pursue which types of foods provoke symptoms: solids, or solids and liquids? Establish the timing. When does the dysphagia start? Is it intermittent or persistent? Is it progressing? If so, over what time period? Are there associated symptoms and clinical conditions?

If solid foods, consider structural causes like esophageal stricture, webbing or narrowing (*Schatzki ring*), and neoplasm; if solids and liquids, a motility disorder like *achalasia* is more likely.

Is there **odynophagia**, or pain on swallowing?

Consider esophageal ulceration from ingestion of aspirin or NSAIDs; caustic ingestion; radiation; or infection with *Candida*, cytomegalovirus, herpes simplex, or HIV.

Change in Bowel Function

To assess bowel function, start with open-ended questions: “How are your bowel movements?” “How often do they occur in a week?” “Do you have any difficulties?” “Have you noticed any change in stool pattern or appearance?” The range of normal frequency is broad and can be as low as three bowel movements per week.

Some patients may complain of passing excessive gas, or *flatus*.

Causes include excessive and repetitive air swallowing (*aerophagia*), ingestion of legumes or other gas-producing foods, intestinal lactase deficiency, and IBS.

Diarrhea

Diarrhea is defined as painless loose or watery stools during $\geq 75\%$ of defecations for the prior 3 months, with symptom onset at least 6 months prior to diagnosis.^{17,18} Stool volume may increase to >200 g in 24 hours.

See Table 19-3, Diarrhea, pp. 659–661.

- Ask about the *duration*. **Acute diarrhea** is defined as diarrhea that lasts less than 14 days, **persistent diarrhea** as lasting 14 to 30 days, and **chronic diarrhea** as more than 30 days.

Acute diarrhea, especially foodborne, is usually caused by infection.¹⁹ *Chronic diarrhea* is typically noninfectious in origin, as in IBS (Crohn disease and ulcerative colitis) or food allergy.

Nosocomial diarrhea is a subset of acute diarrhea that starts in the hospital, generally after 72 hours, and is less than 2 weeks in duration. The most common is *Clostridium difficile* infection.²⁰

- Ask about the *characteristics of the diarrhea*, including volume, frequency, and consistency.

High-volume frequent watery stools are usually from the small intestine; small-volume stools with tenesmus or diarrhea with mucus, pus, or blood occur in rectal inflammatory conditions.

- Is there mucus, pus, or blood? Is there associated *tenesmus*, a constant urge to defecate, accompanied by pain, cramping, and involuntary straining?
- Does diarrhea occur at night?

Nocturnal diarrhea is usually pathologic.

- Are the stools greasy or oily? Frothy? Foul-smelling? Floating on the surface because of excessive gas?

Oily residue, sometimes frothy or floating, occurs with *steatorrhea* (fatty diarrheal stools) from malabsorption in celiac sprue, pancreatic insufficiency, and small bowel bacterial overgrowth.

- Explore associated features that are important in identifying possible causes. These include current and alternative medications, especially antibiotics, recent travel, diet patterns, baseline bowel habits, and risk factors for immunocompromise.

Diarrhea is common with use of penicillin and macrolides, magnesium-based antacids, metformin, and herbal and alternative medicines.

In patients with recent hospitalizations or antibiotic use or those that are immunocompromised, it is important to consider *C. difficile* infection.²⁰

Constipation

Ask about stool characteristics identified by the Rome IV criteria,⁵ which stipulate that **constipation** should be present for the last 3 months with symptom onset at least 6 months prior to diagnosis and should have at least

two of the following conditions: less than three bowel movements per week, $\geq 25\%$ or more defecations with either straining or sensation of incomplete evacuation, lumpy or hard stools, or manual facilitation.^{17,18}

See Table 19-4, Constipation, p. 662.

In *primary* or *functional constipation*, the cause cannot be identified from the history and physical examination. Types include normal transit, slow transit, impaired expulsion (from pelvic floor dysfunction), and combined causes. *Secondary* or *organic constipation* has an identified underlying cause, which may include medications, amyloidosis, diabetes, and central nervous system disorders.^{21,22}

- Check if the patient actually looks at the stool and can describe its color and bulk.

Thin, pencil-like stool occurs in an obstructing “apple-core” lesion of the distal colon.

- What remedies has the patient tried? Do medications or stress play a role? Are there associated systemic disorders?

Anticholinergic agents, antidepressants, calcium-channel blockers, calcium and iron supplements, and opioids can cause medication-induced constipation. Constipation also occurs with diabetes, hypothyroidism, hypercalcemia, hypomagnesemia, multiple sclerosis, Parkinson disease, and systemic sclerosis.

- Occasionally, there is no passage of either stool or gas (*obstipation*).

Obstipation signifies intestinal obstruction.

- Inquire about the color of stools. Is there *melena*, or black tarry stools, or *hematochezia*, stools that are red or maroon-colored? Determine the quantity and frequency of any blood.

See Table 19-5, Black and Bloody Stools, p. 663.

Melena may appear with as little as 100 mL of blood from upper GI bleeding; hematochezia, if more than 1,000 mL of

blood, is usually from lower GI bleeding, but if massive can have an upper GI source.

- Is the blood mixed in with stool or on the surface? Does the blood appear as streaks on the toilet paper or is it more copious?

Blood on the surface or toilet paper may point to the presence of hemorrhoids.

Jaundice

Jaundice (or *icterus*) is a yellowish discoloration of the skin and sclerae from increased levels of *bilirubin*, a bile pigment derived chiefly from the breakdown of hemoglobin. Jaundice is usually apparent when plasma bilirubin is >3 mg/dL. The yellow color may have a greenish tinge in patients with longstanding jaundice, due to oxidation of bilirubin to biliverdin.²³

Carotenemia, the presence of the orange pigment *carotene* in the blood due to ingestion of carrots, presents as a yellow discoloration of the skin, especially palms and soles, but not the sclera or mucous membranes.²³

Normally, the hepatocytes conjugate unconjugated bilirubin with bile salts, making the bile water soluble, in order to excrete the conjugated bilirubin into bile. Bile is stored in the gallbladder and secreted via the cystic duct into the common bile duct during fat digestion. The common bile duct also directly drains the hepatic ducts from the liver. More distally, the common bile duct and the pancreatic ducts converge and empty into the duodenum at the ampulla of Vater. Mechanisms of jaundice are listed in [Box 19-3](#).

Box 19-3. Mechanisms of Jaundice

- Increased production of bilirubin
- Decreased uptake of bilirubin by the hepatocytes
- Decreased ability of the liver to conjugate bilirubin
- Decreased excretion of bilirubin into the bile, resulting in absorption of conjugated bilirubin back into the blood

Predominantly unconjugated bilirubin occurs from the first three mechanisms, as in hemolytic anemia (increased production) and Gilbert syndrome.

Impaired excretion of conjugated bilirubin is seen in viral hepatitis; cirrhosis; primary biliary cirrhosis; and drug-induced cholestasis from drugs such as oral contraceptives, methyl testosterone, and chlorpromazine.

Intrahepatic jaundice can be *hepatocellular*, from damage to the hepatocytes, or *cholestatic*, from impaired excretion as a result of damaged hepatocytes or intrahepatic bile ducts.

Extrahepatic jaundice arises from obstruction of the extrahepatic bile ducts, most commonly the common bile ducts.

Gallstones or pancreatic, cholangio-, or duodenal carcinoma may obstruct the common bile duct.

In patients with jaundice, pay special attention to the associated symptoms and setting in which the illness occurred. What was the *color of the urine and stool* as the patient became ill? When the level of conjugated bilirubin increases in the blood, it may be excreted into the urine, turning the urine a dark yellowish brown or tea color. Unconjugated bilirubin is not water soluble, so it is not excreted into urine. Is there any associated pain?

Dark urine indicates impaired excretion of bilirubin into the GI tract.

Painless jaundice points to malignant obstruction of the bile ducts, seen in duodenal or pancreatic carcinoma; painful jaundice is commonly infectious in origin, as in hepatitis A and cholangitis.²³

Ask also about the *color of the stools*. When excretion of bile into the intestine is completely obstructed, the stools become gray or light colored, or *acholic*, without bile.

Acholic stools may occur briefly in viral hepatitis; they are common in obstructive jaundice.

Does the skin itch without other obvious explanation? Is there associated pain? What is its pattern? Has it been recurrent in the past?

Itching or *pruritus* occurs in cholestatic or obstructive jaundice when bilirubin levels are markedly elevated.²³

Ask about risk factors for liver diseases (Box 19-4).

Box 19-4. Risk Factors for Liver Disease

- *Infectious hepatitis*: Travel or meals in areas of poor sanitation, ingestion of contaminated water or foodstuffs (*hepatitis A*); parenteral or mucous membrane exposure to infectious body fluids such as blood, serum, semen, and saliva, especially through sexual contact with an infected partner or use of shared needles for injection drug use (*hepatitis B*); illicit injection drug use or blood transfusion (*hepatitis C*). Hepatitis B is also endemic in certain regions of the world and can present in patients with no risk factors.
- *Nonalcoholic steatohepatitis* in patients with metabolic syndrome
- *Alcoholic hepatitis* or *alcoholic cirrhosis*: screen patients carefully about alcohol use
- *Toxic liver damage* from medications, industrial solvents, environmental toxins, or some anesthetic agents
- *Gallbladder disease* or *prior surgery* that may result in extrahepatic biliary obstruction
- *Hereditary disorders* such as family history of hemolytic anemia or liver disease, such as hemochromatosis, α -1-antitrypsin deficiency, Wilson disease

Urinary Symptoms

General questions include: “Do you have any difficulty passing urine?” “How often do you go?” “Do you have to get up at night? How often?” “How much urine do you pass at a time?” “Is there any pain or burning?” “Do you ever rush to urinate in time?” “Do you ever leak any urine? Or find yourself wet unintentionally?” Does the patient sense when the bladder is full and when voiding occurs?

See Table 19-6, Urinary Frequency, Nocturia, and Polyuria, pp. 664–665.

Involuntary voiding or lack of awareness suggests cognitive or neurosensory deficits.

Ask women if sudden coughing, sneezing, or laughing causes loss of urine. Roughly half of young women report this experience even before bearing

children. Occasional leakage is not necessarily significant. Ask older men, “Do you have trouble starting your stream?” “Do you have to stand close to the toilet to void?” “Is there a change in the force or size of your stream, or straining to void?” “Do you hesitate or stop in the middle of voiding?” “Is there dribbling when you’re through?”

Stress incontinence arises from decreased intraurethral pressure (see pp. 630–631).

These problems are common in men with partial bladder outlet obstruction from benign prostatic hyperplasia or urethral stricture.

Suprapubic Pain. Disorders in the urinary tract may cause pain in either the abdomen or the back. Bladder disorders may cause suprapubic pain.

In bladder infection, pain in the lower abdomen is typically dull and pressure-like. In sudden overdistention of the bladder, pain is often agonizing; in contrast, chronic bladder distention is usually painless.

Pain from sudden overdistention accompanies acute urinary retention.

Dysuria, Urgency, or Frequency. Infection or irritation of the bladder or urethra frequently leads to pain on urination, usually felt as a burning sensation. Some clinicians refer to this as *dysuria*. Women may report internal urethral discomfort, sometimes described as a pressure, or an external burning from the flow of urine across irritated or inflamed labia. Men typically feel a burning sensation proximal to the glans penis. In contrast, prostatic pain is felt in the perineum and occasionally in the rectum.

Painful urination accompanies *cystitis* (bladder infection), urethritis, and urinary tract infections, bladder stones, tumors, and, in men, acute prostatitis. Women report internal burning in urethritis, and external burning in vulvovaginitis.

Urgency. Other commonly associated urinary symptoms are *urgency*, an unusually intense and immediate desire to void, sometimes leading to

involuntary voiding or urge incontinence, and *frequency*, or abnormally frequent voiding. Ask about any related fever or chills; blood in the urine; or any pain in the abdomen, flank, or back (see Fig. 19-9). Men with partial obstruction to urinary outflow often report hesitancy in starting the urine stream, straining to void, reduced caliber and force of the urinary stream, or dribbling as voiding is completed.²⁴

Urgency suggests urinary tract infection (UTI) or irritation from possible urinary calculi. Frequency is common in UTI and bladder neck obstruction. In men, painful urination without frequency or urgency suggests urethritis. Associated flank or back pain suggests pyelonephritis.^{25,26}

See Table 22-3, Abnormalities of the Prostate, p. 743, in Chapter 22, Anus, Rectum, and Prostate.

Polyuria and Nocturia. Two additional terms describe important changes in patterns of urination. *Polyuria* refers to a significant increase in 24-hour urine volume, roughly defined as exceeding 3 L. It should be distinguished from *urinary frequency*, which can be either the high volume (*polyuria*) or low volume (*oliguria*). *Nocturia* refers to urinary frequency at night, sometimes defined as awakening the patient more than once; urine volumes may be large or small. Clarify the patient's daily total fluid intake and how much occurs in the evening.

Causes of polyuria include the high fluid intake of psychogenic polydipsia and poorly controlled diabetes, the decreased secretion of antidiuretic hormone (ADH) of central diabetes insipidus, and the decreased renal sensitivity to ADH of nephrogenic diabetes insipidus.

Urinary Incontinence. Up to 30% of older adults are concerned about *urinary incontinence*, an involuntary loss of urine that can be socially restricting and cause problems with hygiene.

If the patient reports incontinence, ask if the patient is leaking small amounts of urine due to increased intraabdominal pressure from coughing, sneezing, laughing, or lifting. Or, following an urge to void, is there an involuntary loss

of large amounts of urine? Is there a sensation of bladder fullness, frequent leakage, or voiding of small amounts but difficulty emptying the bladder?

See Table 19-7, Urinary Incontinence, pp. 666–667.

There are five broad categories of incontinence. In *stress* incontinence, increased abdominal pressure causes bladder pressure to exceed urethral resistance—there is poor urethral sphincter tone or poor support of bladder neck. In *urge* incontinence, urgency is followed by involuntary leakage due to uncontrolled detrusor contractions that overcome urethral resistance. In *overflow* incontinence, neurologic disorders or anatomic obstruction from pelvic organs or the prostate limit bladder emptying until the bladder becomes overdistended.^{27–29}

Bladder control involves complex neuroregulatory and motor mechanisms (see p. 616). Several central or peripheral nerve lesions affecting S2 to S4 can affect normal voiding. Does the patient sense when the bladder is full? And when voiding occurs?

Functional incontinence arises from impaired cognition, musculoskeletal problems, or immobility. Combined stress and urge incontinence is called *mixed* incontinence.

In addition, the patient's functional status may affect voiding behaviors even when the urinary tract is intact. Is the patient mobile? Alert? Able to respond to voiding cues and reach the bathroom? Is alertness or voiding affected by medications?

Hematuria. Blood in the urine, or *hematuria*, is a major cause for concern. When visible to the naked eye, it is called *gross hematuria*; the urine may appear obviously bloody. Blood may be detected only during microscopic urinalysis, known as *microscopic hematuria*; smaller amounts of blood may tinge the urine with a pinkish or brownish cast. In women, be sure to distinguish menstrual blood from hematuria. If the urine is reddish, ask about medications that might discolor the urine. Test the urine with a dipstick and microscopic examination before you diagnose hematuria.

Myoglobin from rhabdomyolysis can also tinge the urine pink in the absence of red cells.

Flank Pain and Ureteral Colic

Disorders of the urinary tract may also cause kidney pain, often reported as flank pain, at or below the posterior costal margin near the CVA. It may radiate anteriorly toward the umbilicus. Kidney pain is a visceral pain usually produced by distention of the renal capsule and typically dull, aching, and steady. Ureteral colic is a dramatically different severe colicky pain radiating around the trunk into the lower abdomen and groin or possibly into the upper thigh, testicle, or labium (Fig. 19-9). Ureteral pain results from sudden distention of the ureter and the renal pelvis. Ask about any associated fever, chills, or hematuria.

Flank pain, fever, and chills signal acute pyelonephritis.

Renal or ureteral colic is caused by sudden obstruction of a ureter, for example, from renal or urinary stones or blood clots.

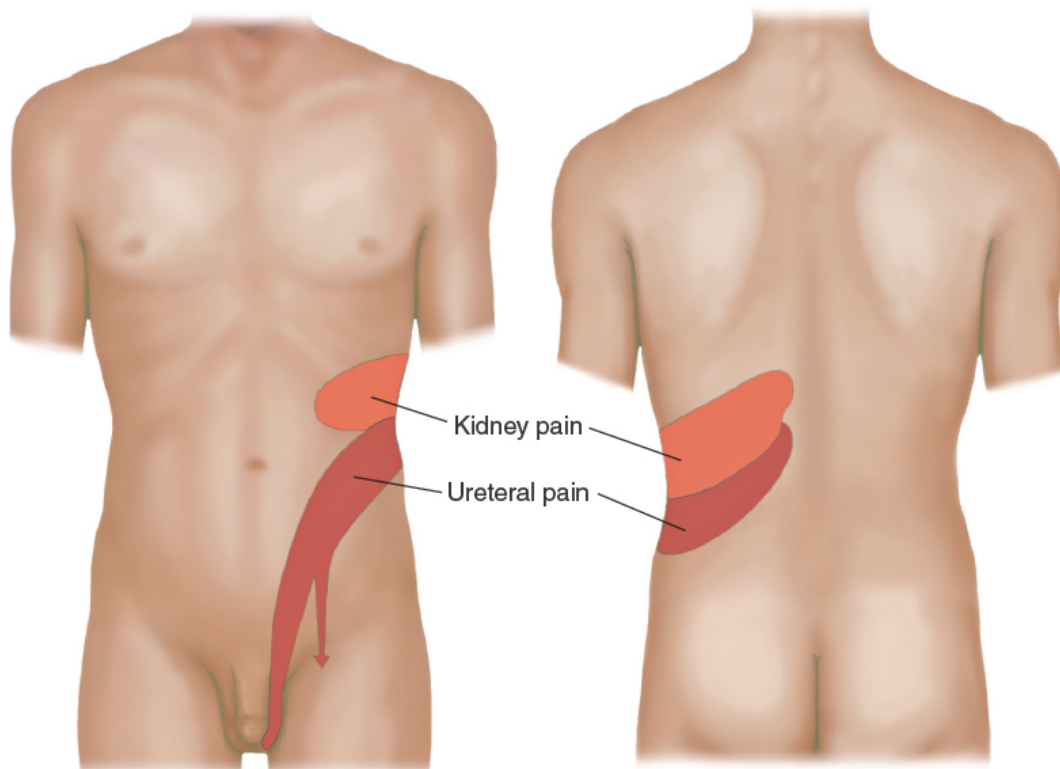

FIGURE 19-9. Radiation of renal and ureteral pain.

PHYSICAL EXAMINATION: GENERAL APPROACH

Once you have carefully interviewed the patient, gathering more information through the physical examination helps narrow the possible causes to specific areas and/or organ systems. A complete physical examination includes a review of patients' vital signs and an inspection of other body areas outside of the GI system, particularly the GU system, cardiopulmonary system, and skin. To begin, explain the steps for examining the abdomen to the patient and ensure you have good lighting. The patient should have an empty bladder. Pay special attention when draping to expose the abdomen, as pictured throughout and detailed in [Box 19-5](#).

Atypical presentations of abdominal pain can be seen in elderly patients who might not mount an adequate response.

Box 19-5. Tips for Examining the Abdomen

- Make the patient comfortable in the supine position, with a pillow under the head and perhaps under the knees.
- Ask the patient to keep the arms at the sides. When the arms are above the head, the abdominal wall stretches and tightens, which hinders palpation.
- *Draping the patient.* Place the drape or sheet at the level of the symphysis pubis, then expose the abdomen by raising the patient's gown to just below the nipple line above the xiphoid process. The groin should be visible, but the genitalia should remain covered. The abdominal muscles should be relaxed to enhance all aspects of the examination, especially palpation.
- Before you begin, ask the patient to point to any areas of pain so that you can examine these areas last.
- Warm your hands by rubbing them together or placing them under lukewarm water.
- Approach the patient calmly and avoid quick, unexpected movements. Avoid having long fingernails that can scratch or scrape the patient's skin.
- Position yourself at the patient's *right side* and proceed in a systematic fashion with inspection, percussion, and palpation. Mentally visualize each organ in the region you are examining. *Watch the patient's face for any signs of pain or discomfort.*
- If necessary, distract the patient with conversation or questions. If the patient is frightened or ticklish, begin palpation with the patient's hand under yours. After a few moments, slip your hand underneath to palpate directly.

TECHNIQUES OF EXAMINATION

Key Components of the Abdominal Examination

Abdomen

- Note the patient's general appearance (demeanor, distress, color, mental status).
- Inspect the surface, contours, and movements of the abdomen including skin temperature, color, and presence of scars or striae.
- Prior to palpation or percussion, place the diaphragm of your stethoscope in one abdominal region and listen for bowel sounds (presence, characteristics, bruits).
- Percuss the abdomen lightly in all four quadrants (tympany, dullness, area of change).
- Palpate lightly with one hand in all four quadrants (masses, tenderness, guarding).
- Palpate deeply with two hands in all four quadrants (liver edge, masses, tenderness, pulsations).
- Check for signs of peritonitis (guarding, rigidity, rebound tenderness).

Liver

- Estimate the liver size along right midclavicular line by percussion.
- Palpate and characterize the liver edge (surface, consistency, tenderness).

Spleen

- Percuss for splenic enlargement along Traube space.
- Palpate for the splenic edge with the patient supine and in the right lateral decubitus position.

Kidneys

- Check for costovertebral angle (CVA) tenderness using fist percussion.

Urinary Bladder

- Percuss the urinary bladder (distention, tenderness).

Special Techniques

- Perform special techniques if indicated (ascites, appendicitis, cholecystitis, ventral hernia, abdominal wall mass).

Abdomen

Inspection. First, observe the general appearance of the patient. A patient who is pale or confused or writhing with discomfort may pinpoint to an illness of higher acuity compared to someone who is lying quietly.

From the right side of the bed, *inspect the surface, contours, and movements of the abdomen*. Watch for bulges or peristalsis. Try to also lower your viewing plane by bending over or stooping down so that you can observe the abdomen tangentially (Fig. 19-10).



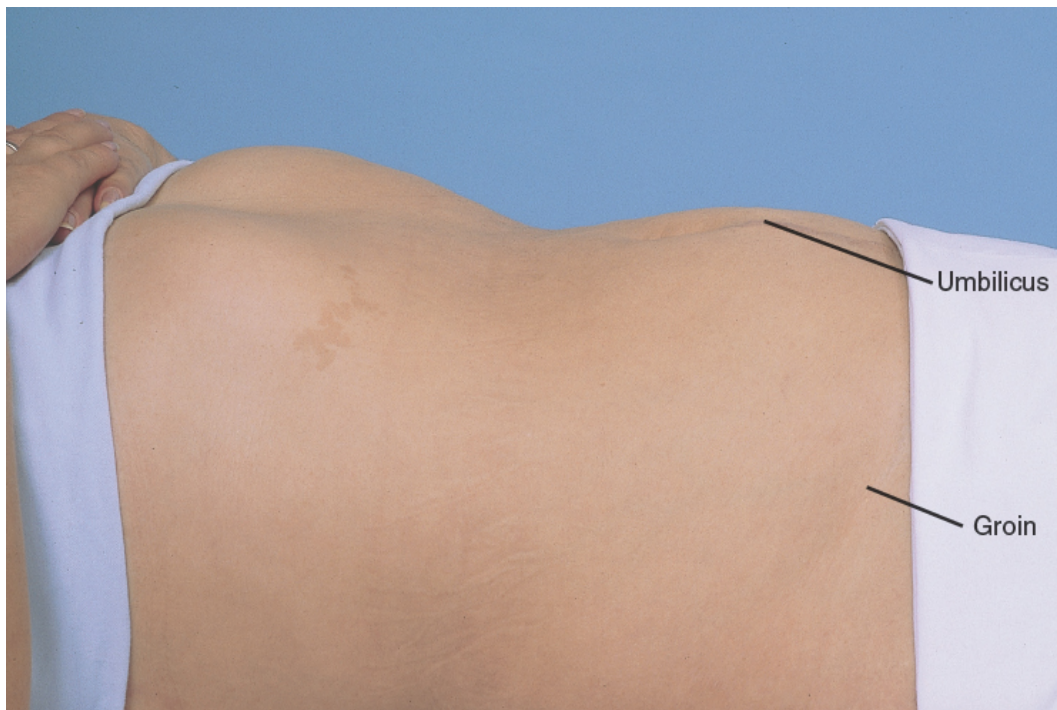

FIGURE 19-10. Inspecting the contours of the abdomen.

Note especially:

- *Skin*, including:

- *Temperature*. Check if the skin is warm or cool and clammy.
- *Color*. Note any bruises, erythema, or jaundice.
- *Scars*. Describe or diagram their location.
- *Striae*. Old silver striae or stretch marks are normal.

Pink–purple striae are a hallmark of Cushing syndrome.

- *Dilated veins*. A few small veins may be visible normally.

Dilated veins suggest portal hypertension from cirrhosis (caput medusae) or inferior vena cava obstruction.

- *Rashes or ecchymoses*

Ecchymosis of the abdominal wall is seen in intraperitoneal or retroperitoneal hemorrhage.

- *Umbilicus*. Observe its contour and location and any inflammation or bulges suggesting a hernia.

See Table 19-8, Localized Bulges in the Abdominal Wall, p. 668.

- *Contour of the abdomen*

- Is it flat, rounded, protuberant, or scaphoid (markedly concave or hollowed)?

See Table 19-9, Protuberant Abdomens, p. 669.

- Do the flanks bulge, or are there any local bulges? Also survey the inguinal and femoral areas.

Observe for the bulging flanks of ascites, the suprapubic bulge of a distended bladder or pregnant uterus and ventral, femoral, or inguinal hernias.

- Is the abdomen symmetric?

Asymmetry suggests a hernia, an enlarged organ, or a mass.

- Are there visible organs or masses? An enlarged liver or spleen may descend below the rib cage.

Inspect for lower abdominal masses or hernias.

- *Pulsations.* The normal aortic pulsation is frequently visible in the epigastrium in thin patients.

Inspect for the increased pulsations of an abdominal aortic aneurysm (AAA) or increased pulse pressure.

Auscultation. Auscultate the abdomen before performing percussion or palpation, maneuvers that may alter the characteristics of the bowel sounds. Place the diaphragm of your stethoscope gently on the abdomen for a maximum of 5 minutes. Listen for bowel sounds, which may consist of clicks and gurgles, occurring at an estimated frequency of 5 to 34 per minute. Frequency within this range is considered to be *normoactive* bowel sounds. Occasionally you may hear the prolonged gurgles or rumbling of hyperperistalsis from “stomach growling,” called *borborygmi*.

Frequency <5 per minute is considered to arise from *hypoactive* bowel sounds and of >34 per minute from *hyperactive* bowel sounds.

Because bowel sounds are widely transmitted through the abdomen, listening in one area, such as the RLQ, is usually sufficient. Although auscultation of the abdomen is common, it might be of limited use. *Changes in bowel sounds heard on auscultation are typically nonspecific and nondiagnostic.*^{30,31}

If an abdominal pulsatile mass is seen on physical examination suggestive of an AAA, *auscultation over the mass* may identify the presence of turbulent flow (*bruits*) within the aorta (Fig. 19-11).

A total of 4% to 20% of healthy individuals have abdominal bruits.³² See Table 19-10, Sounds in the Abdomen, p. 670.

Friction rubs are infrequently found on abdominal examination but can occur over the liver, spleen, or an abdominal mass.

Friction rubs are present in hepatoma, gonococcal infection around the liver, splenic infarction, and pancreatic carcinoma.

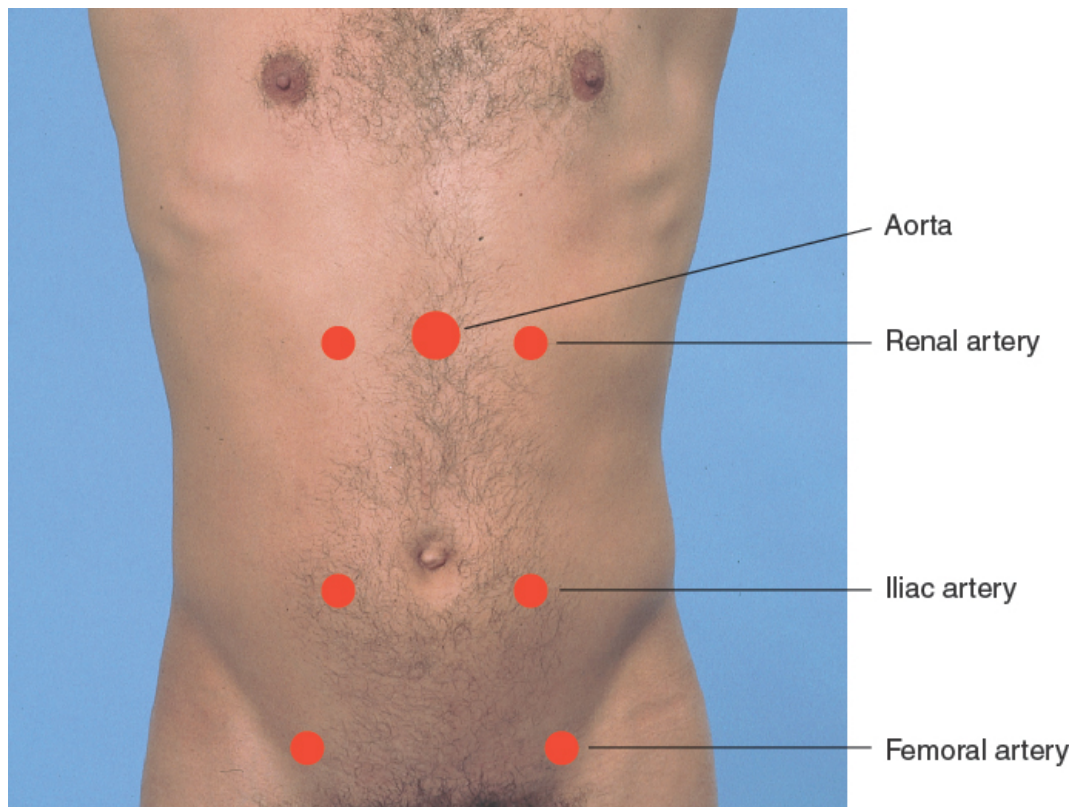

FIGURE 19-11. Abdominal auscultatory areas for bruits.

Percussion. Percussion helps you assess the amount and distribution of gas in the abdomen, viscera and masses that are solid or fluid-filled, and the size of the liver and spleen.

*Percuss the abdomen lightly in all four quadrants to determine the distribution of **tympany** and **dullness**. Tympany usually predominates because of gas in the GI tract, but scattered areas of dullness from fluid and feces are also common.*

A protuberant abdomen that is tympanitic throughout suggests intestinal obstruction or paralytic ileus. See Table 19-9, Protuberant Abdomens, p. 669.

- Note any dull areas suggesting an underlying mass or enlarged organ. This observation will guide subsequent palpation.

Dull areas characterize an intrauterine pregnancy, an ovarian tumor, a distended bladder, large volume ascites, or a large

liver or spleen.

- On each side of a protuberant abdomen, note where abdominal tympany changes to the dullness of solid posterior structures.

Dullness in both flanks prompts further assessment for ascites (see pp. 646–647).

- Briefly percuss the lower anterior chest above the costal margins. On the right, you will usually find the dullness of the liver; on the left, the tympany that overlies the gastric air bubble and the splenic flexure of the colon.

In the rare condition of *situs inversus*, organs are reversed—air bubble on the right, liver dullness on the left.

Palpation

Light Palpation. Gentle palpation aids detection of abdominal tenderness, muscular resistance, and some superficial organs and masses.

Keeping your hand and forearm on a horizontal plane, with fingers together and flat on the abdominal wall, palpate the abdomen with a light gentle dipping motion. As you move your hand to different quadrants, raise it just off the skin. Gliding smoothly, palpate in all four quadrants (Fig. 19-12).



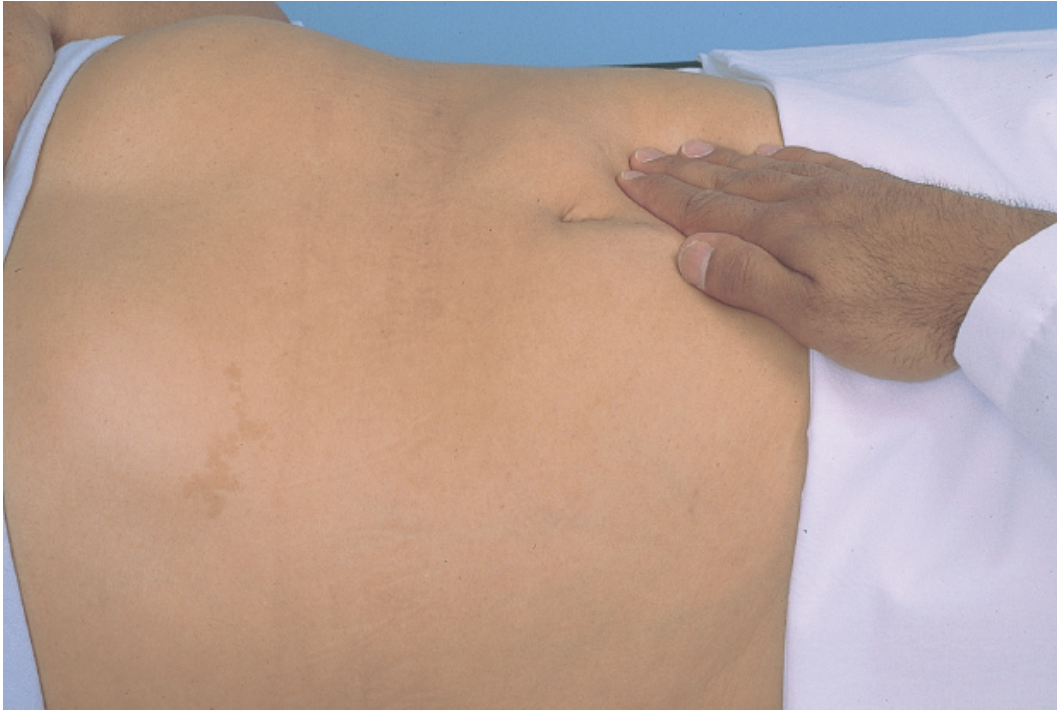

FIGURE 19-12. Using one hand to lightly palpate the abdomen in all four quadrants.

Identify any superficial organs, masses or hernias and any area of tenderness or increased resistance to palpation. If resistance is present, try to distinguish voluntary guarding from **involuntary guarding** or rigidity. *Voluntary guarding* usually decreases with the techniques listed below.

Involuntary guarding or rigidity typically persists despite these maneuvers, suggesting peritonitis.

- Ask the patient to bend the lower extremities at the hip to make the abdominal muscles less tense.
- Ask the patient to mouth-breathe with the jaws wide open.
- Palpate after asking the patient to exhale, which usually relaxes the abdominal muscles.

Deep Palpation. Deep palpation is usually required to delineate the liver edge, the kidneys, and abdominal masses. Use one hand over the other to perform this technique. Again, using the palmar surfaces of your fingers, press down in all four quadrants (Fig. 19-13). Identify any masses; note their location, size, shape, consistency, tenderness, pulsations, and any mobility

with respiration or pressure from the examining hand. Correlate your findings from palpation with their percussion notes.

Abdominal masses may be categorized in several ways: physiologic (pregnant uterus), inflammatory (diverticulitis), vascular (an AAA), neoplastic (colon cancer), or obstructive (a distended bladder or dilated loop of bowel).

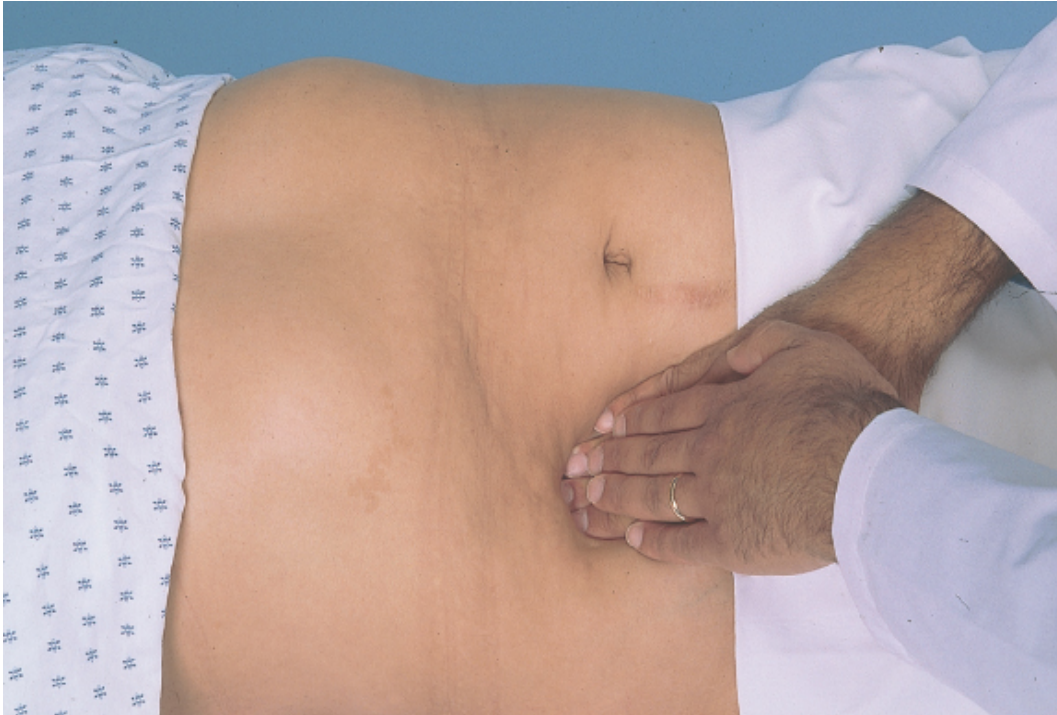

FIGURE 19-13. Using two hands to deeply palpate the abdomen in all four quadrants.

Assessing Possible Peritonitis. Inflammation of the parietal peritoneum, or peritonitis, signals an acute intraabdominal inflammatory process requiring further urgent evaluation and workup.³² Signs of peritonitis include a *positive cough test*, *involuntary guarding*, *rigidity*, ***rebound tenderness***, and *percussion tenderness*.

When positive, these signs roughly double the likelihood of peritonitis; rigidity makes peritonitis almost four times more likely.³⁹ Causes include any inflammatory, infectious or ischemic intraabdominal process, such as appendicitis, diverticulitis, cholecystitis, bowel ischemia or perforation.

Even before palpation, ask the patient to cough and identify where the cough produces pain. Then palpate gently, starting with one finger then with your hand, to localize the area of pain. As you palpate, check for the peritoneal signs of guarding, rigidity, and rebound tenderness (Box 19-6).

Box 19-6. Signs of Peritonitis

- *Guarding* is a voluntary contraction of the abdominal wall, often accompanied by a grimace that may diminish when the patient is distracted.
- *Rigidity* is an involuntary reflex contraction of the abdominal wall from peritoneal inflammation that persists over several examinations.
- *Rebound tenderness* refers to pain expressed by the patient after the examiner presses down on an area of tenderness and suddenly removes the hand. To assess rebound tenderness, ask the patient, “Which hurts more, when I press or let go?” Press down with your fingers firmly and slowly, then withdraw your hand quickly. *The maneuver is positive if withdrawal produces pain.* Percuss gently to check for percussion tenderness.

See also Table 19-11, Tender Abdomens, pp. 671–672.

Liver

Because the rib cage shelters most of the liver, direct assessment is limited. Liver size and shape can be estimated by palpation and percussion. Pressure from your palpating hand helps you to evaluate the surface, consistency, and tenderness of the liver. Percussion helps you approximate the liver size.

In chronic liver disease, finding an enlarged palpable liver edge below the ribs is suggestive of an enlarged liver and cirrhosis.³²

Percussion. *Estimate the size of the liver by percussion.* Measure the vertical span of liver dullness in the right midclavicular line after carefully locating the midclavicular line to improve accurate measurement (Fig. 19-14). Use a light to moderate percussion strike, because a heavier strike can lead to underestimates of liver size.³³ Starting at a level well below the umbilicus in the RLQ (in an area of tympany, not dullness), percuss upward toward the liver. Identify the lower border of dullness in the midclavicular line (Fig. 19-15).

Estimates of liver span by percussion have a 60% to 70% correlation with actual span.

Next, identify the upper border of liver dullness. Starting at the nipple line, percuss downward in the midclavicular line until lung resonance shifts to liver dullness, as shown in [Figure 19-15](#). Gently displace a woman's breast as necessary to be sure that you start in a resonant area. Now, measure the distance between your two points in centimeters—this is the vertical span of liver dullness. If the liver seems enlarged, outline the lower edge by percussing medially and laterally.

The span of liver dullness is increased when the liver is enlarged. The span of liver dullness is decreased when the liver is small or when there is free air below the diaphragm, as from a perforated bowel or hollow viscus.

Liver dullness may be displaced downward by the low diaphragm of chronic obstructive pulmonary disease. Span, however, remains normal.

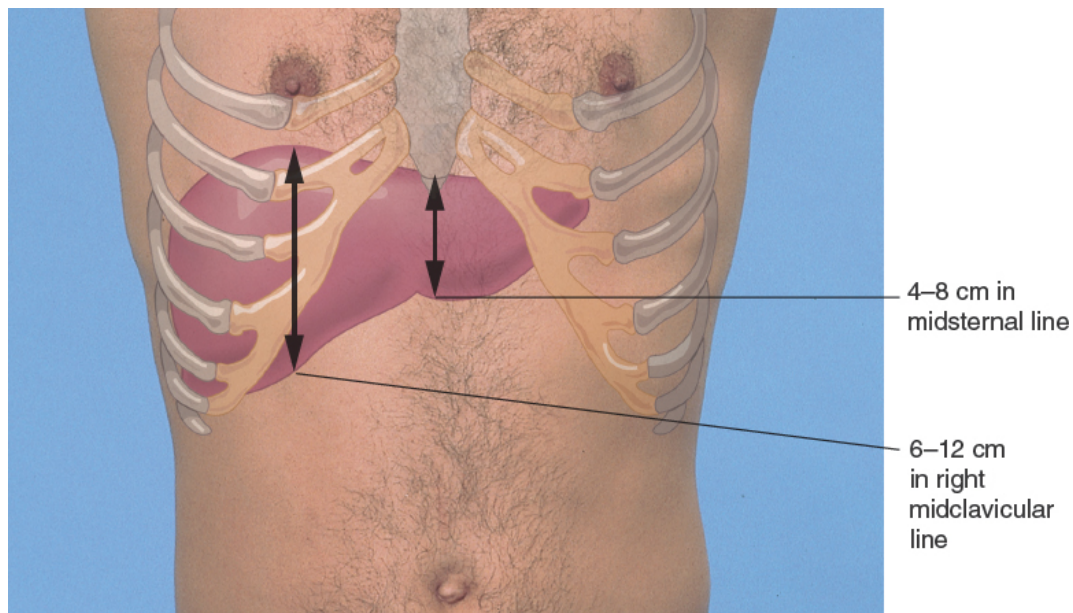

FIGURE 19-14. Area of percussion for estimating liver size along the right midclavicular line.

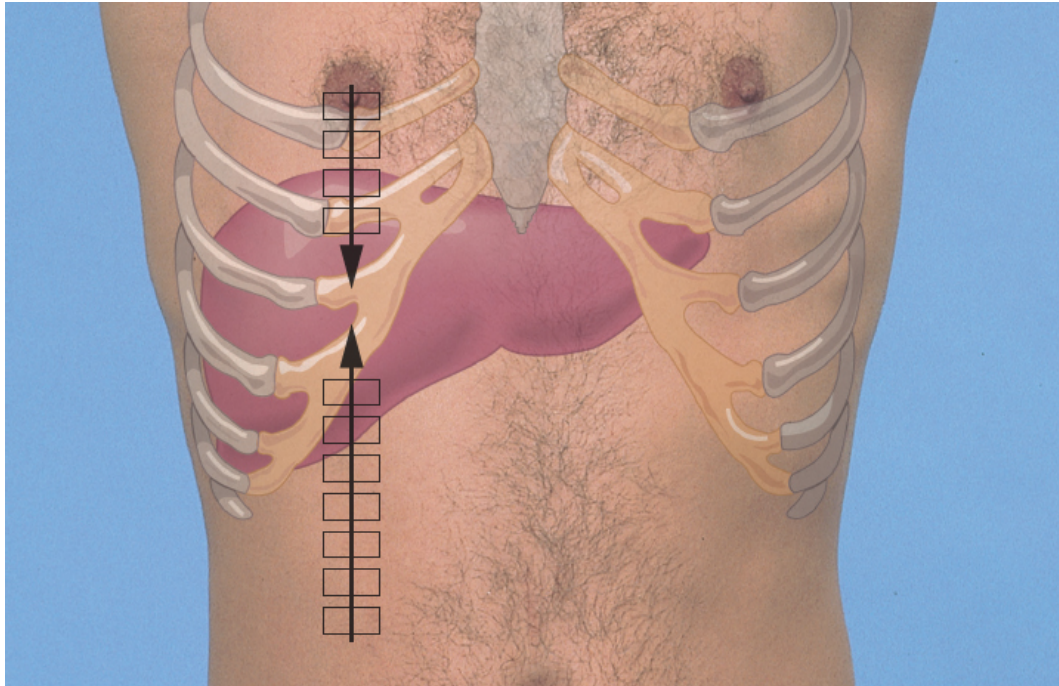

FIGURE 19-15. Percussing for liver dullness.



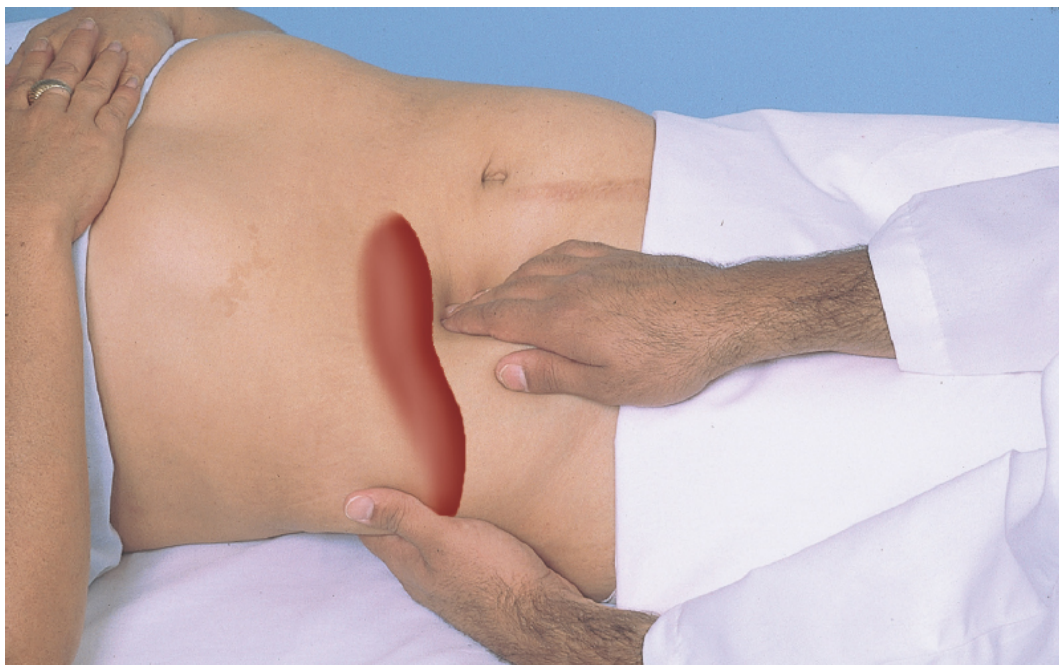

FIGURE 19-16. Palpating for the liver edge.

Palpation. *Palpate for the liver edge* below the right costal margin. Place your right hand on the patient's right abdomen lateral to the rectus muscle, with your fingertips (Fig. 19-16). This is done to prevent mistaking the rectus

muscle for the underlying and adjacent liver. Also place your hand *well below where you would expect the lower border of the liver, which you previously percussed*. Starting palpation too close to the right costal margin risks missing the lower edge of an enlarged liver that extends into the RLQ. Some examiners point their fingers up toward the patient's head, whereas others prefer a somewhat more oblique position. In either case, press gently in and up.

Ask the patient to take a deep breath. Try to feel the liver edge as the air-filled lungs and the diaphragm push the liver down to meet your fingertips. When palpable, the normal liver edge is soft, distinct in outline, and with a smooth surface. If you feel the edge, slightly lighten the pressure of your palpating hand so that the liver can slip under your fingerpads and you can feel its anterior surface. Note any tenderness (the normal liver may be slightly tender).

Firmness or hardness of the liver, bluntness or rounding of its edge, and surface irregularity are suspicious for liver disease.

On inspiration, the liver is palpable about 3 cm below the right costal margin in the midclavicular line. Some patients breathe more with the chest than with the diaphragm. It may be helpful to ask such patients to “breathe with the abdomen,” which brings the liver, as well as the spleen and kidneys, into a palpable position during inspiration.

An obstructed distended gallbladder may merge with the liver, forming a firm oval mass below the liver edge and an area that is dull to percussion.

To palpate the liver edge, you may have to adapt your examining pressure to the thickness and resistance of the abdominal wall. If you cannot feel the edge, move your palpating hand closer to the costal margin and try again. *A palpable liver edge does not reliably indicate hepatomegaly.*

See Table 19-12, Liver Enlargement: Apparent and Real, p. 673.

Trace the liver edge both laterally and medially. Palpation through the rectus muscles is especially difficult. Describe the liver edge and measure its distance from the right costal margin in the midclavicular line.



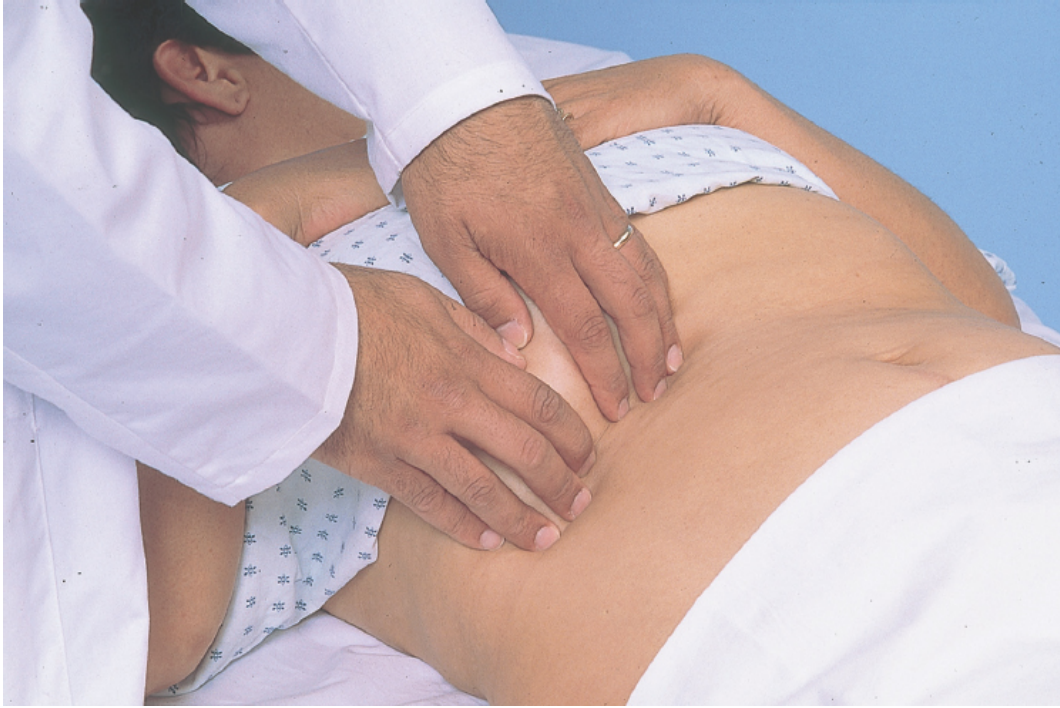

FIGURE 19-17. Hooking technique for palpating the liver edge.



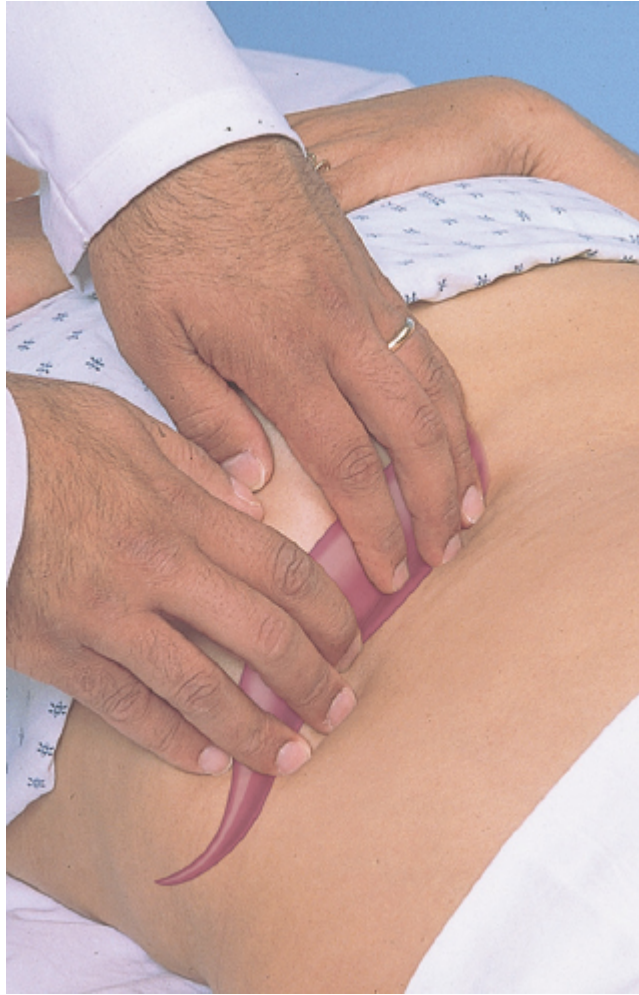

FIGURE 19-18. Applying the “hooking” technique to palpate the liver edge.

Hooking Technique. The “hooking technique” may be helpful, especially when the patient is obese. Stand to the right of the patient’s chest. Place both hands, side by side, on the right abdomen below the border of liver dullness. Press in with your fingers and up toward the costal margin (Fig. 19-17). Ask the patient to take a deep breath. The liver edge shown in Figure 19-18 is palpable with the fingerpads of both hands.

Spleen

When a spleen enlarges, it expands anteriorly, downward, and medially, often replacing the tympany of stomach and colon with the dullness of a solid organ. It then becomes palpable below the costal margin. Dullness to percussion suggests splenic enlargement but may be absent when enlarged

spleens lie above the costal margin. Continue to examine the patient from the patient's right side.

Percussion. Two techniques may help you to detect *splenomegaly*, an enlarged spleen:

Percussion is moderately accurate in detecting splenomegaly (sensitivity, 60% to 80%; specificity, 72% to 94%).³⁴

- *Percuss the left lower anterior chest wall* roughly from the border of cardiac dullness at the sixth rib to the anterior axillary line and down to the costal margin, an area termed *Traube (semilunar) space*. As you percuss along the routes marked by the arrows in the Figures 19-19 and 19-20, you should note tympany. If tympany is prominent, especially laterally, splenomegaly is unlikely.

If percussion dullness is present, palpation correctly detects splenomegaly more than 80% of the time.³⁴

Fluid or solids in the stomach or colon may also cause dullness in Traube space.

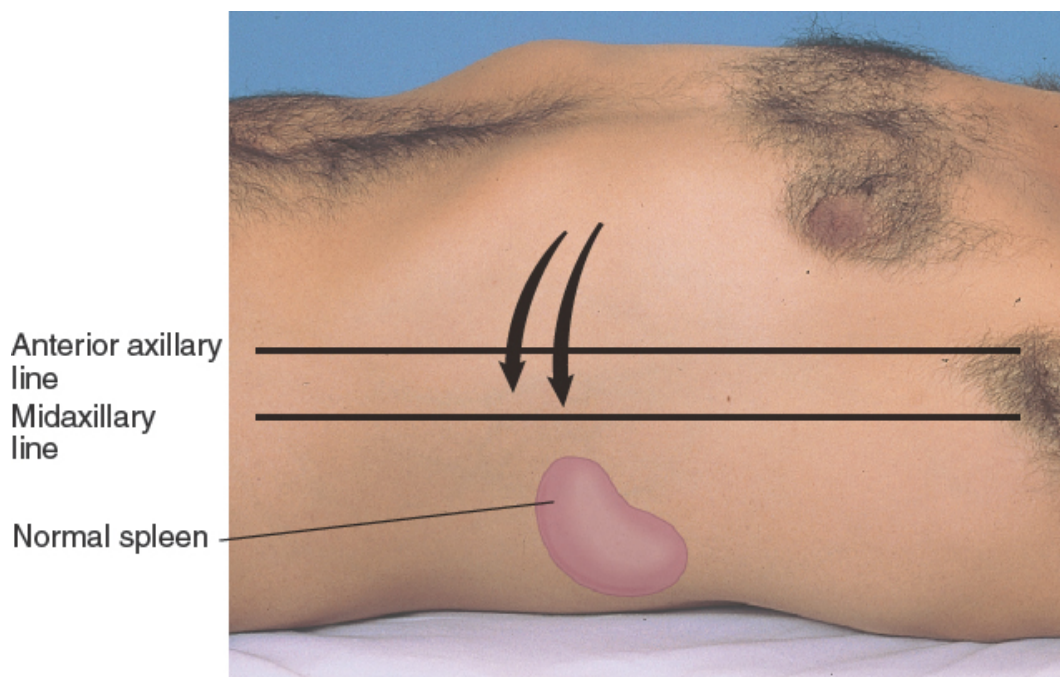

FIGURE 19-19. Area of percussion to detect splenic enlargement along Traube space.

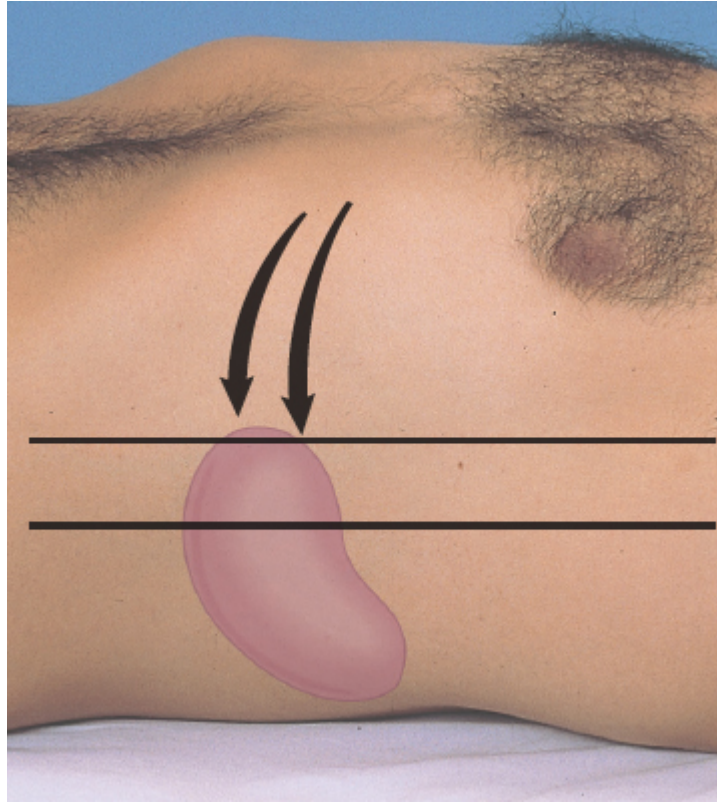

FIGURE 19-20. Area of percussion dullness in splenic enlargement.

- *Check for a splenic percussion sign (Castell sign).* Percuss the lowest interspace in the left anterior axillary line (Fig. 19-21). This area is usually tympanitic. Then ask the patient to take a deep breath to let the air-filled lungs and diaphragm push the spleen and percuss again. When spleen size is normal, the percussion note usually remains tympanitic despite this downward displacement by the diaphragm.

A change in percussion note from tympany to dullness on inspiration is a *positive splenic percussion sign*, but this sign is only moderately useful for detecting splenomegaly (Fig. 19-22).

If either or both of these tests are positive, pay extra attention to palpation of the spleen.

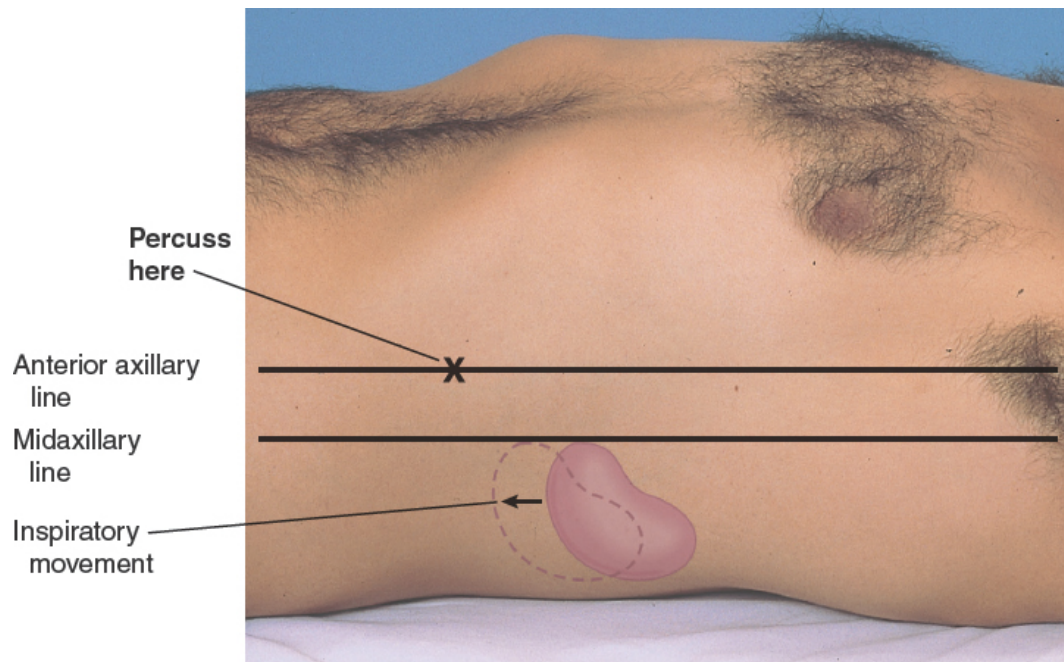

FIGURE 19-21. Percussion tympany on most inferior interspace along left anterior axillary line on deep inspiration (negative splenic percussion sign).

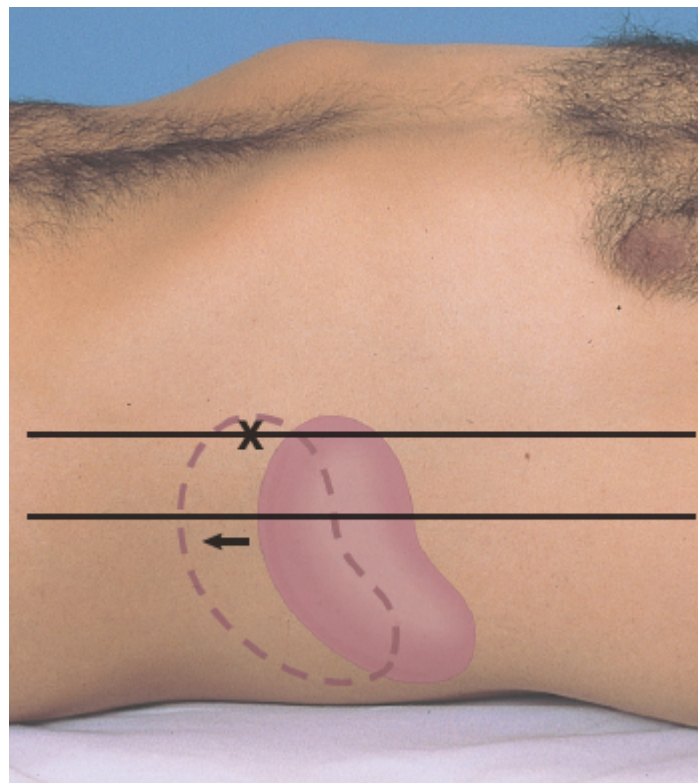

FIGURE 19-22. Percussion dullness on most inferior interspace along left anterior axillary line on deep inspiration (positive splenic percussion sign).

Palpation. *Palpate for the splenic edge.* To enhance relaxation of the abdominal wall, the patient should keep arms at the sides and, if needed, flex the hips and legs. With your left hand, reach over and around the patient to support and press forward the lower left rib cage and adjacent soft tissue. With your right hand below the left costal margin, press in toward the spleen. *Begin palpation low enough so that you can detect an enlarged spleen. If your hand is too close to the costal margin, you will not be able to reach up under the rib cage.* The examiner may miss an enlarged spleen by starting palpation too high in the abdomen.

Splenomegaly is eight times more likely when the spleen is palpable.³² Causes include portal hypertension, hematologic malignancies, HIV infection, infiltrative diseases like amyloidosis, and splenic infarct or hematoma.

- Ask the patient to take a deep breath. Try to feel the tip or edge of the spleen as it comes down to meet your fingertips (Fig. 19-23). Note any tenderness, assess the splenic contour, and measure the distance between the spleen's lowest point and the left costal margin. Approximately 5% of normal adults have a palpable spleen tip.

The spleen tip, illustrated in Figure 19-24, is just palpable deep to the left costal margin.



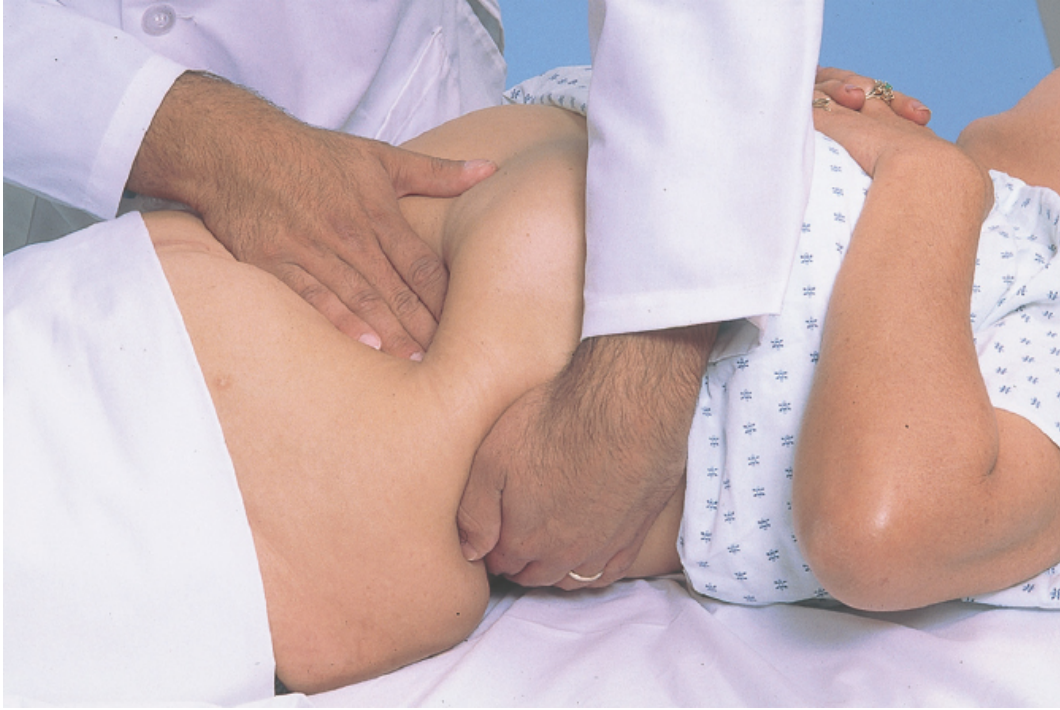

FIGURE 19-23. Palpating for the splenic edge.

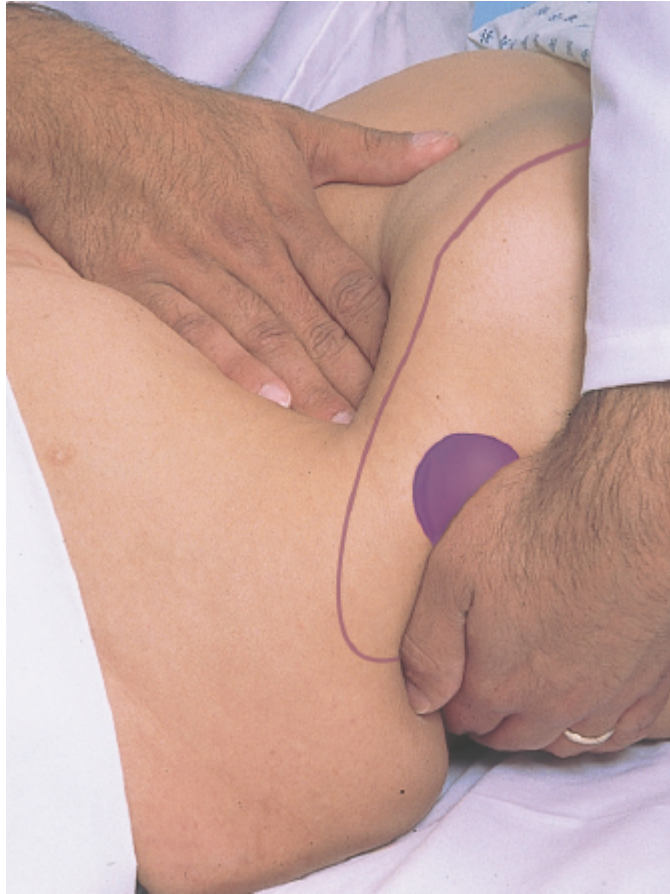

FIGURE 19-24. Spleen tip (purple) palpable below costal margin.

- Repeat with the patient lying on the right side with the hips and knees partially flexed ([Fig. 19-25](#)). In this position, gravity may bring the spleen forward and to the right into a palpable location ([Fig. 19-26](#)).



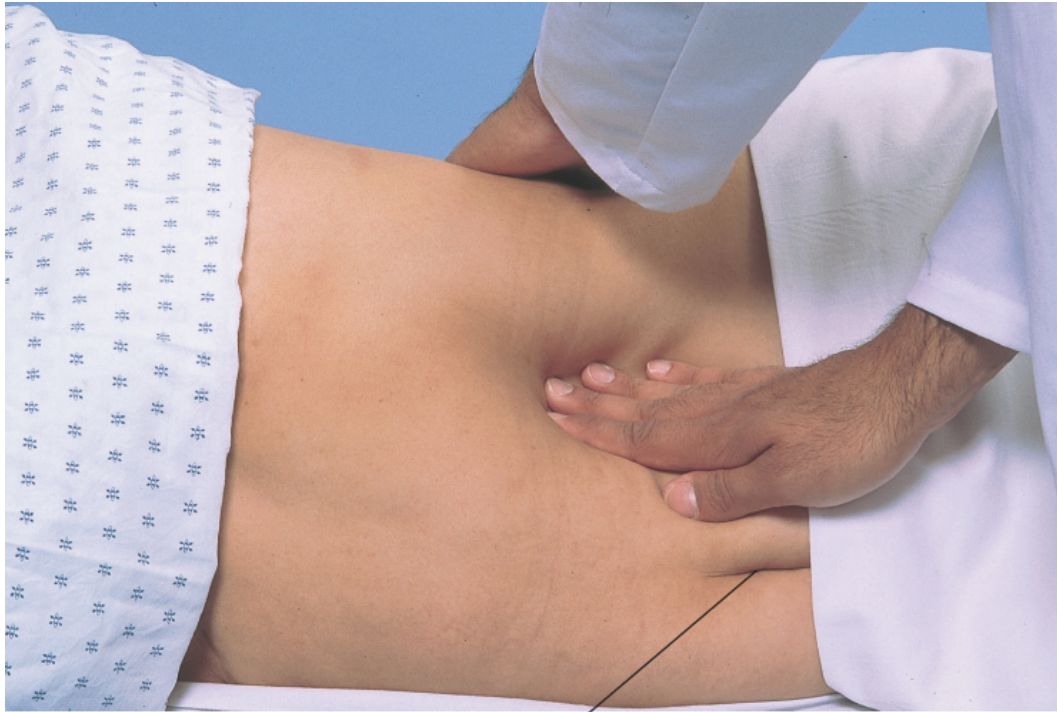

Umbilicus

FIGURE 19-25. Palpating the splenic edge with patient lying on right side.

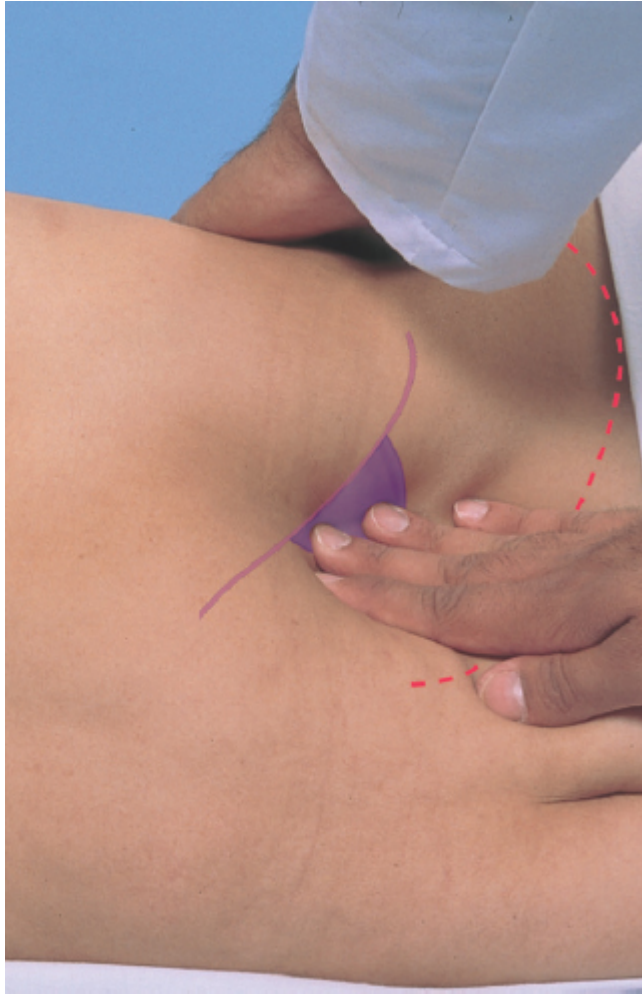

FIGURE 19-26. Edge of enlarged spleen palpable about 2 cm below the right costal margin on deep inspiration.

Kidneys

The kidneys are retroperitoneal and usually not palpable unless markedly enlarged.

Percussion. *Assess percussion tenderness over the CVA.* In patients suspected to have renal colic or pyelonephritis, *CVA tenderness* can be elicited due to inflammation of the renal capsule. Start by explaining the maneuver to the patient. Place the palm of one hand along the CVA area. Then make a fist with the other hand and strike the hand already on the CVA with the ulnar surface of your fist (Fig. 19-27). Use enough force to cause a perceptible but painless jar or thud on the area.

Pain with pressure or fist percussion supports pyelonephritis if associated with fever and dysuria but may also be musculoskeletal.

To save the patient from repositioning, integrate this assessment into your examination of the posterior thorax, lungs, or back.



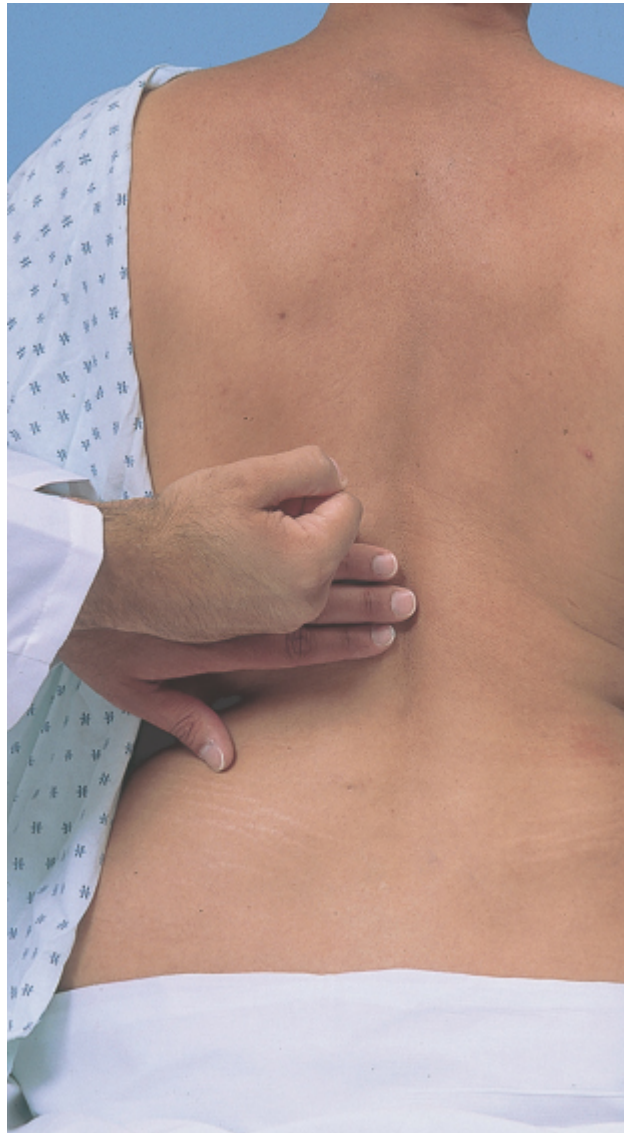

FIGURE 19-27. Fist percussion to detect costovertebral angle (CVA) tenderness.

Urinary Bladder

Normally, the urinary bladder is not palpable unless it is distended above the symphysis pubis.

Percussion. *Percuss for dullness and the height of the urinary bladder above the symphysis pubis.* Bladder volume must be 400 to 600 mL before dullness appears.³² On palpation, the dome of the distended bladder feels smooth and round. Check for tenderness.

Causes of bladder distention are outlet obstruction from a urethral stricture or prostatic hyperplasia; medication side effects; and neurologic disorders, such as stroke and multiple sclerosis.

Suprapubic tenderness is common in bladder infection.

Aorta

Palpation. *Identify aortic pulsations.* Press firmly deep in the epigastrium, slightly to the left of the midline, and identify the aortic pulsations. In adults over age 50 years, assess the width of the aorta by pressing deeply in the upper abdomen with one hand on each side of the aorta (Figs. 19-28 to 19-30). In this age group, a normal aorta is not more than 3 cm wide (average, 2.5 cm, excluding the thickness of the skin and abdominal wall). Detection of pulsations is affected by abdominal girth and the diameter of the aorta.

Risk factors for AAA are age ≥ 65 years, history of smoking, male gender, and a first-degree relative with a history of AAA repair.³⁵

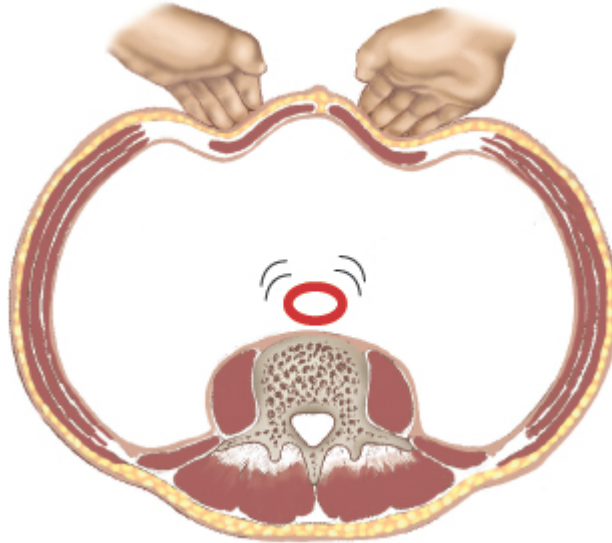

FIGURE 19-28. Detecting aortic pulsations by applying firm pressure on epigastrium, cross section.

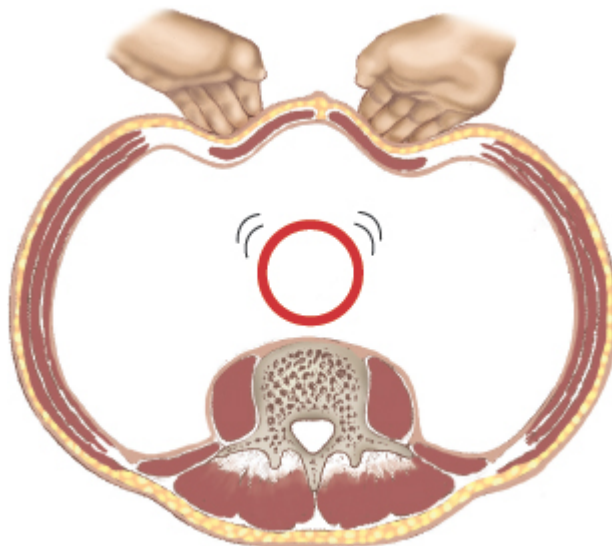

FIGURE 19-29. Identifying expanded aortic width on pressure on firm application of pressure on epigastrium, cross section.

A periumbilical or upper abdominal mass with expansile pulsations that is ≥ 3 cm in diameter suggests an AAA. Sensitivity of palpation increases as AAAs enlarge: for widths of 3 to 3.9 cm, 29%; 4 to 4.9 cm, 50%; ≥ 5 cm, 76%, but caution is warranted for palpating a large pulsatile mass. Consider assessment by ultrasound or radiology.^{35,36}

Pain may signal rupture. Rupture is 15 times more likely in AAAs >4 cm than in smaller aneurysms and carries an 85% to 90% mortality rate.^{35–37}



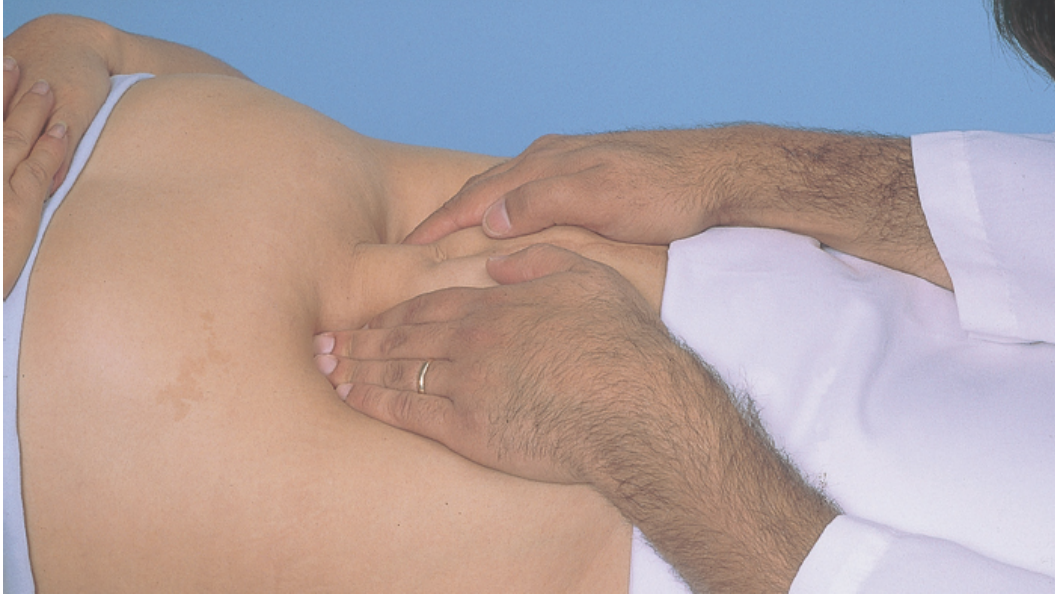

FIGURE 19-30. Palpating the epigastrium on both sides of the aorta.

SPECIAL TECHNIQUES

Assessment techniques exist for ascites, appendicitis, acute cholecystitis, ventral hernia, and abdominal wall mass.

Assessing Possible Ascites

A protuberant abdomen with bulging flanks is suspicious for *ascites*, the most common complication of cirrhosis.³⁸ Because ascitic fluid characteristically sinks with gravity, whereas gas-filled loops of bowel rise, dullness appears in the dependent areas of the abdomen. There are two techniques for comparative percussion for detecting ascites:

- *Percuss from area of central tympany to area of dullness on supine patient.* Start with the patient supine then percuss for dullness outward in several directions from the central area of tympany in the abdomen. Map the border between tympany and dullness (Fig. 19-31).

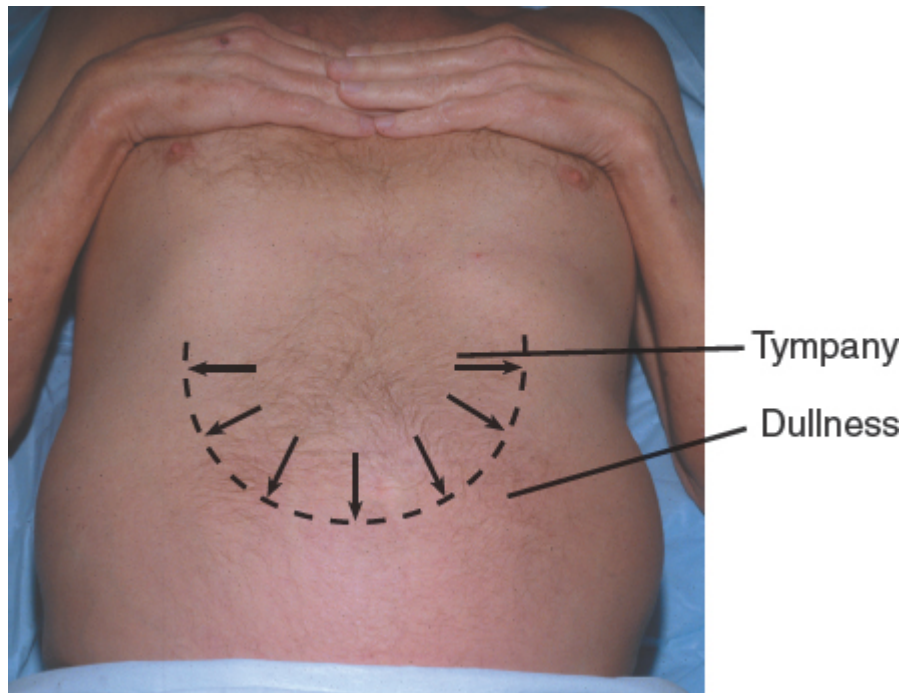

FIGURE 19-31. Area and direction outward to map percussion dullness from ascites.

Ascites reflects the increased hydrostatic pressure in cirrhosis (the most common cause of ascites), heart failure, constrictive pericarditis, or inferior vena cava or hepatic vein obstruction. It may signal decreased osmotic pressure in nephrotic syndrome, malnutrition, or ovarian cancer.

- *Test for shifting dullness.* Percuss the border of tympany and dullness with the patient supine, then ask the patient to roll onto one side. Percuss and mark the borders again. In a person without ascites, the border between tympany and dullness usually stays relatively constant (Fig. 19-32).

In ascites, dullness shifts to the more dependent side, whereas tympany shifts to the top. Sensitivity of this test is 83% with a specificity of 56%.³⁸

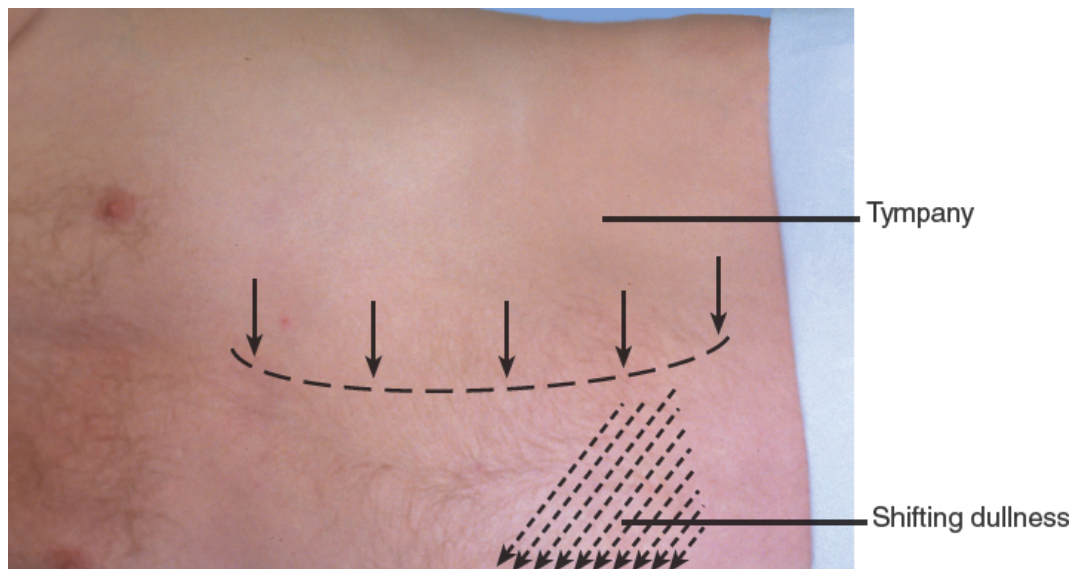

FIGURE 19-32. Area of percussion for shifting dullness with the patient turned to right side.

A previously utilized test to detect an impulse transmitted through ascitic fluid from one flank to the opposite side (test for a *fluid wave*) is often negative until ascites is quite obvious, and the test is sometimes positive even in people without ascites.

Identifying an Organ or a Mass in an Abdomen with Ascites. Try to *ballotte* the organ or mass, exemplified here by an enlarged liver (Fig. 19-33). Straighten and stiffen the fingers of one hand together, place them on the abdominal surface, and make a brief jabbing movement directly toward the anticipated structure. This quick movement often displaces the fluid so that your fingertips can briefly touch the surface of the structure through the abdominal wall (Fig. 19-34).

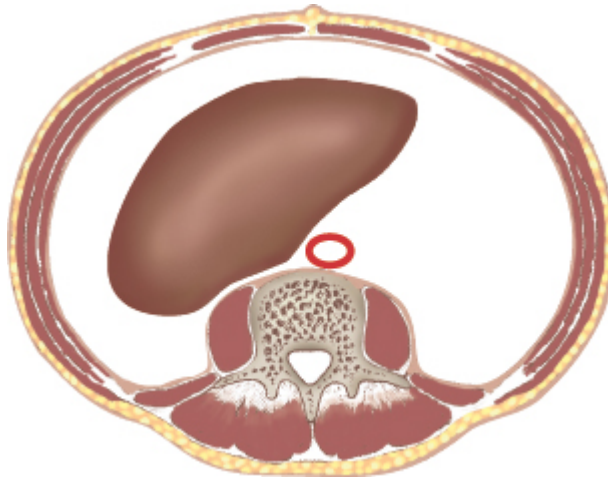

FIGURE 19-33. Note enlarged liver surrounded by ascitic fluid.

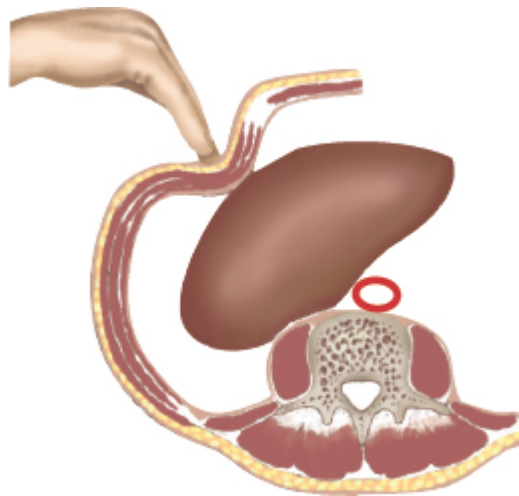

FIGURE 19-34. Displacement of ascitic fluid by ballottement allowing palpation of liver.

Assessing Possible Appendicitis

Appendicitis is a common cause of acute abdominal pain especially in the RLQ. Assess for signs of **McBurney point tenderness**, **Rovsing sign** (indirect tenderness), the **psoas sign**, and the **obturator sign**.

Appendicitis is twice as likely in the presence of RLQ tenderness, Rovsing sign (indirect tenderness), and the psoas sign; it is three times more likely if there is **McBurney point tenderness (McBurney sign)**.³⁹

- Palpate carefully for an area of local tenderness. Classically, *McBurney point* lies 2 in from the anterior superior iliac spine on a line drawn from that process to the umbilicus (Fig. 19-35).

Localized tenderness anywhere in the RLQ, even in the right flank, suggests *appendicitis*.

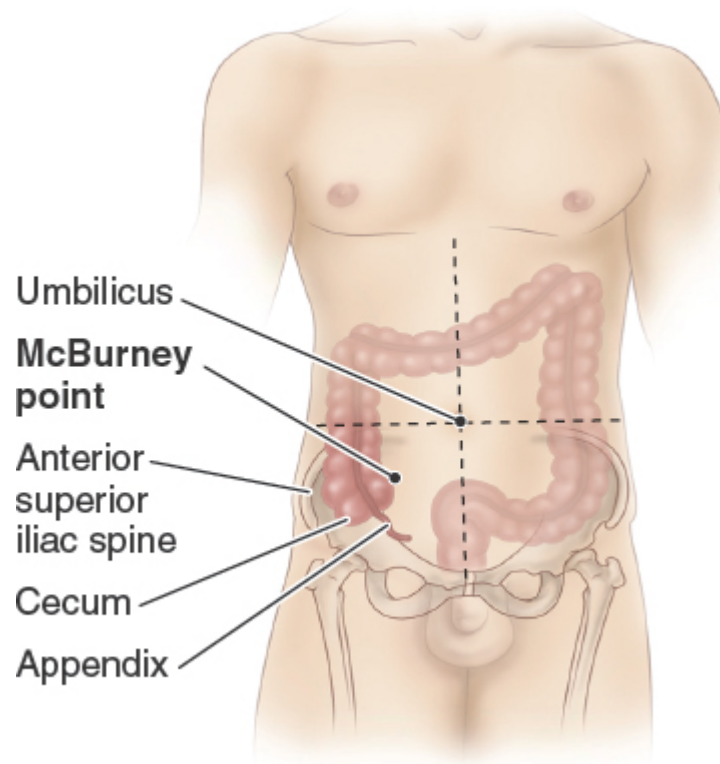

FIGURE 19-35. Surface projection of pelvis, cecum, and appendix showing McBurney point. (From Honan L. *Focus on Adult Health: Medical-Surgical Nursing*. 2nd ed. Wolters Kluwer; 2019, Fig. 24-2.)

- Palpate the tender area for guarding, rigidity, and rebound tenderness.
Early voluntary guarding may be replaced by involuntary muscular rigidity and signs of peritoneal inflammation. There may also be RLQ pain on quick withdrawal or deferred rebound tenderness.
- Palpate for **Rovsing sign** (*indirect tenderness*) and referred rebound tenderness. With the patient supine, press deeply and evenly in the *LLQ*. Then quickly withdraw your fingers.

Pain in the RLQ during *left*-sided pressure is a *positive Rovsing sign*.

- Assess the *psoas sign*. With the patient supine, place your hand just above the patient's right knee and ask the patient to raise that thigh against your hand. Alternatively, ask the patient to turn onto the left side. Then extend the patient's right thigh at the hip. Flexion of the thigh at the hip makes the psoas muscle contract; extension stretches it.

Increased abdominal pain on either technique is a *positive psoas sign*, suggesting irritation of the right psoas muscle by an inflamed retrocecal appendix.

- Though less helpful, assess the *obturator sign*. Flex the patient's right thigh at the hip, with the knee bent, and rotate the leg internally at the hip. This maneuver stretches the internal obturator muscle. Internal rotation of the hip is described on p. 643.

Right hypogastric pain is a *positive obturator sign*, from irritation of the right obturator internus muscle by an inflamed appendix located in the pelvis. This sign has very low sensitivity.

- *Perform a rectal examination and, in women, a pelvic examination.* These maneuvers have low sensitivity and specificity, but they may identify an inflamed appendix atypically located within the pelvic cavity or other causes of the abdominal pain.

Right-sided rectal tenderness suggests appendicitis but may also be caused by an inflamed adnexa or seminal vesicle.

Assessing Possible Acute Cholecystitis

When a patient present with RUQ pain suspicious for acute cholecystitis but does not have any tenderness on palpation in the RUQ, the test for **Murphy sign** can be performed.

Deeply palpate the RUQ at the location of the patient's pain. Ask the patient to take a deep breath, which forces the liver and gallbladder down toward the examining fingers.

A sharp halting in inspiratory effort due to pain from palpation of the gallbladder on examination is a *positive Murphy sign*. When positive, Murphy sign triples the likelihood of acute cholecystitis.³⁹ Of note, this finding is only useful in a patient who does not have tenderness in the RUQ with regular palpation.

Assessing Ventral Hernias

Ventral hernias are hernias in the abdominal wall exclusive of groin hernias. If you suspect but do not see an umbilical or incisional hernia, ask the patient to raise both legs off the table or perform a Valsalva maneuver to increase intraabdominal pressure.

The bulge of a hernia will usually appear with this action, but should not be confused with *diastasis recti*, which is a benign 2- to 3-cm gap in the rectus muscles often seen in obese and postpartum patients.

Inguinal and femoral hernias are discussed in [Chapter 20](#), Male Genitalia, and [Chapter 21](#), Female Genitalia.

Strangulated inguinal, femoral, or scrotal hernias merit prompt surgical evaluation. See discussion of strangulated scrotal hernias on pp. 685–687.

Abdominal Wall Mass

Occasionally, there are masses in the abdominal wall rather than inside the abdominal cavity. Ask the patient either to raise the head and shoulders or to strain down, thus tightening the abdominal muscles. Feel for the mass again.

A mass in the abdominal wall remains palpable; an intraabdominal mass is obscured by muscular contraction.

RECORDING YOUR FINDINGS

Note that initially you may use sentences to describe your findings; later you will use phrases. The style below contains phrases appropriate for most

write-ups.

Recording the Abdominal Examination

“Abdomen is protuberant, soft and nontender; no palpable masses or hepatosplenomegaly. Liver span is 7 cm in the right midclavicular line; edge is smooth and palpable 1 cm below the right costal margin. Spleen and kidneys not felt. No costovertebral angle (CVA) tenderness.”

OR

“Abdomen is flat. No bowel sounds heard. It is firm and boardlike, with increased tenderness, guarding, and rebound in the right lower quadrant. Liver percusses to 7 cm in the midclavicular line; edge not felt. Spleen and kidneys not felt. No palpable masses. No CVA tenderness. Psoas sign positive.”

These findings suggest peritonitis from possible appendicitis.

HEALTH PROMOTION AND COUNSELING: EVIDENCE AND RECOMMENDATIONS

Important Topics for Health Promotion and Counseling

- Viral hepatitis
- Colon cancer

Viral Hepatitis

Hepatitis A. An estimated 4,000 new cases of hepatitis A virus (HAV) occurred in 2016.⁴⁰ HAV infection is rarely fatal; it does not cause a chronic hepatitis, and deaths usually occur only in those with other liver diseases. Viral transmission is primarily person to person through the fecal–oral route and can be reduced by handwashing with soap and water after using the bathroom or changing diapers and before preparing or eating food.⁴¹

Hepatitis A vaccination, initially recommended in 1996, has been associated with a more than 90% decrease in the annual number of reported HAV cases

in the United States. The Advisory Committee on Immunization Practices (ACIP) recommends hepatitis A vaccination for all children at age 1 year, for persons with chronic liver disease, and for groups at increased risk of acquiring HAV—persons traveling to or working in countries with high endemic rates of infection, men who have sex with men, injection and illicit drug users, persons with occupational risk for infection, and persons who have clotting-factor disorders.⁴² During a widespread outbreak, healthy individuals who have not been vaccinated may be considered for vaccination.

Postexposure prophylaxis among previously unvaccinated individuals is a single dose of immune globulin administered as soon as possible, ideally within 2 weeks. Recommendations for immune globulin apply to close personal contacts of persons with confirmed HAV; co-workers of infected food handlers; and staff and attendees (and their household members) of child care centers where HAV has been diagnosed in children, staff, or households of attendees. Hepatitis A vaccine is additionally recommended if the person also has an indication for vaccination. The vaccine alone may be administered at any time before traveling to endemic areas.

Hepatitis B. Hepatitis B virus (HBV) infection is a more serious health threat than hepatitis A; the fatality rate for acute infection can be up to 1.5%, and HBV infection can become chronic.^{40,43} HBV is spread by the blood, semen, or other bodily fluids of an infected person; sexual contact, injection drug use, and perinatal transmission are the most common pathways. Most infections in healthy adults are self-limited, with elimination of the virus and development of immunity. The Centers for Disease Control and Prevention (CDC) estimated that about 21,000 new cases of HBV occurred in the United States in 2016. Risk of chronic HBV infection is highest when the immune system is immature; chronic infection occurs in up to 90% of infected infants and 30% of children infected before age 6 years. Chronic HBV infection also develops more often in persons who are immunosuppressed or have diabetes. About 15% to 25% of those with chronic HBV infection die from cirrhosis or liver cancer, accounting for nearly 2,000 deaths each year in the United States. Most persons with chronic infection are asymptomatic until the onset of advanced liver disease.

HBV infection is preventable. The HBV vaccine, first recommended in the early 1980s, has led to a 90% decline in the annual incidence of newly reported cases. The ACIP recommends universal vaccination for all infants beginning at birth as well as for previously unvaccinated children younger than 19 years.⁴³ For adults, vaccine recommendations target high-risk groups (Box 19-7). HBV infection is also treatable. The U.S. Preventive Services Task Force (USPSTF) concluded that antiviral treatment in patients with chronic HBV could improve health outcomes and recommended screening for HBV in persons at high risk for infection (grade B), including those born in countries with a high endemic prevalence of HBV infection, unvaccinated U.S.-born persons whose parents were from countries with a high endemic prevalence of HBV infection, persons with HIV, injection drug users, men who have sex with men, and household contacts or sexual partners of HBV-infected persons.⁴⁴ The CDC also recommends screening persons on hemodialysis or who are receiving immunosuppressive therapy.⁴⁵ The USPSTF (grade A) and ACIP recommend screening all pregnant women.^{43,46}

Box 19-7. Recommendations for Hepatitis B Vaccination: High-Risk Groups and Settings

- *Sexual contacts*, including sex partners of hepatitis B surface antigen–positive persons, people with more than one sex partner in the prior 6 months, people seeking evaluation and treatment for sexually transmitted infections, and men who have sex with men
- *Persons with percutaneous or mucosal exposure to blood*, including injection drug users, household contacts of antigen-positive persons, residents and staff of facilities for the developmentally disabled, health care workers, persons with diabetes, and dialysis patients
- *Others*, including travelers to endemic areas, people with chronic liver disease and HIV infection, and people seeking protection from hepatitis B infection who do not acknowledge a specific risk factor
- *All adults in high-risk settings*, such as sexually transmitted infection clinics, HIV testing and treatment programs, drug-abuse treatment programs and programs for injection drug users, correctional facilities, programs for men having sex with men, chronic hemodialysis facilities and end-stage renal disease programs, and facilities for people with developmental disabilities

Source: Schillie S et al. *MMWR Morb Mortal Wkly Rep*. 2018;67(15):455–458.

Hepatitis C. Hepatitis C virus (HCV), is the most prevalent chronic bloodborne pathogen in the United States. Anti-HCV antibody is detectable in just under 2% of the population, although prevalence is markedly

increased in high-risk groups.⁴⁷ In 2016, the CDC estimated that just over 40,000 cases of acute HCV infection occurred in the United States with over 18,000 HCV-related deaths.⁴⁰ HCV is mainly transmitted by percutaneous exposures, particularly injection drug use, health care workers with needlestick injury or mucosal exposure to HCV-positive blood, blood transfusion or organ transplantation before 1992, and transfusion with clotting factors before 1987. Other causes include long-term hemodialysis, getting an unregulated tattoo, and birth from an HCV-positive mother; sexual transmission is uncommon, although it occurs among HIV-positive persons, particularly among men who have sex with men. Hepatitis C becomes a chronic illness in more than 75% of those who are infected and is a major risk factor for subsequently developing cirrhosis and hepatocellular carcinoma and for undergoing transplantation for end-stage liver disease. However, the majority of persons with chronic HCV are unaware of being infected.

Screening tests for HCV are very sensitive. Antiviral treatment regimens can achieve high rates of sustained virologic response (aviremia 24 weeks or more after completing treatment) and improve clinical outcomes. Consequently, the USPSTF concluded that screening for hepatitis C infection is of moderate benefit for persons at high risk for infection as well as those born between 1945 and 1965 (grade B).⁴⁷

Colorectal Cancer

Epidemiology. Colorectal cancer is the third most frequently diagnosed cancer among both men and women (over 140,000 total new cases annually) and the third leading cause of cancer death (around 50,000 deaths) in the United States.⁴⁸ Overall, about 80% of new cases and nearly 90% of deaths occur after age 55; the median age at diagnosis is 67 years and the median age at death is 73 years.⁴⁹ The lifetime risk for being diagnosed with colorectal cancer is about 4%, while the lifetime risk for dying from colorectal cancer is just under 2%.⁵⁰

Prevention. Colorectal cancer incidence and mortality rates have been gradually but steadily declining in the United States over the past three decades.⁵⁰ These trends are attributed to changes in risk factor prevalence,

such as decreased tobacco use; increased uptake of screening, which both prevents cancers and increases detection of early-stage curable cancers; and improved treatments.⁵¹ The strongest risk factors for colorectal cancer are increasing age; personal history of colorectal cancer, adenomatous polyps, or longstanding inflammatory bowel disease (IBD); and family history of colorectal neoplasia—particularly with diagnoses in multiple first-degree relatives, a single first-degree relative diagnosed before age 60, or a hereditary colorectal cancer syndrome.⁵² While the lifetime risk of colorectal cancer is extremely high in patients with hereditary syndromes, about 75% of colorectal cancers arise in people without any obvious hereditary risk or family history.⁵³

Prevention. The most effective prevention strategy is to screen for and remove precancerous adenomatous polyps. Screening programs using fecal blood testing or flexible sigmoidoscopy have been shown in randomized trials to reduce the risk of developing colorectal cancer by about 5% to 25%.^{54,55} Physical activity, aspirin, and other NSAIDs, and postmenopausal combined hormone replacement therapy (estrogen and progestin) also protect against colorectal cancer.⁵²

The USPSTF recommends low-dose aspirin for preventing cardiovascular disease and colorectal cancer in select adults age 50 to 59 years with an increased 10-year cardiovascular disease risk (grade B recommendation).⁴⁹ In contrast, it recommends individualized decision making for adults age 60 to 69 years (grade C). Hormone therapy for cancer chemoprevention is not advised; women receiving combined therapy were actually more likely to present with advanced-stage colorectal cancers, and they had a nonsignificantly higher risk than women receiving placebo for colorectal cancer mortality.⁵⁶ Furthermore, hormone therapy is associated with increased risks for breast cancer, cardiovascular events, and venous thromboembolism.^{57–59} There is no convincing evidence that dietary changes or taking supplements can prevent colorectal cancer.⁵²

Screening. Screening tests include stool tests that detect occult fecal blood, such as fecal immunochemical tests and high-sensitivity guaiac-based tests, and those that detect abnormal DNA in the stool. Endoscopic tests are also used for screening, including colonoscopy, which visualizes the entire colon

and can remove polyps, and flexible sigmoidoscopy, which visualizes the distal 60 cm of the bowel. CT colonography is used to image the colon. Any abnormal finding on a stool test, imaging study, or flexible sigmoidoscopy warrants further evaluation with colonoscopy. Screening programs using fecal blood testing or flexible sigmoidoscopy have been shown in randomized trials to reduce the risk of colorectal cancer death by about 15% to 30%.⁶⁰

Although colonoscopy is the gold standard diagnostic test for screening, there is no direct evidence from randomized trials that screening with colonoscopy reduces colorectal cancer incidence or mortality. Additionally, no randomized trials have evaluated the efficacy of screening with CT colonography or fecal DNA tests (which are now combined with fecal immunochemical tests).

Guidelines. The USPSTF, the American Cancer Society, and the U.S. Multi-Society Task Force on Colorectal Cancer all published guidelines strongly endorsing colorectal cancer screening.^{61–63} The USPSTF, which gives a grade A recommendation for colorectal cancer screening in average-risk adults from the ages of 50 to 75, suggests multiple screening options (Box 19-8). Performing digital rectal examination to test for fecal occult blood is not recommended for colorectal cancer screening.

Box 19-8. Screening for Colorectal Cancer

Screening recommendations—U.S. Preventive Services Task Force 2016

- **Adults age 50 to 75 yrs—options (grade A recommendation)**
 - Stool-based tests
 - Fecal immunochemical test (FIT) annually
 - High-sensitivity guaiac-based fecal occult blood testing annually
 - FIT-DNA testing every 1 or 3 yrs
 - Direct visualization tests
 - Colonoscopy every 10 yrs
 - Sigmoidoscopy every 5 yrs
 - Flexible sigmoidoscopy every 10 yrs with FIT every 3 yrs
 - CT colonography every 5 yrs
- **Adults age 76 to 85 yrs—individualized decision making (grade C recommendation),** decisions should take into consideration life expectancy and previous screening. Previously unscreened adults might benefit from screening.

- **Adults older than age 85—do not screen (grade D recommendation)**, because “competing causes of mortality preclude a mortality benefit that would outweigh the harms”

Although screening reduces colorectal cancer incidence and mortality, only about two-thirds of the adult U.S. population is current with recommended screening, while more than a quarter has never been screened.⁶⁴ Colonoscopy is the most commonly used test, although people may prefer other tests, such as fecal occult blood tests, because they are safer and easier to perform.

Higher-risk persons, based on personal history of colorectal neoplasia or longstanding IBD, or a family history of colorectal neoplasia, are advised to begin screening at a younger age, usually with colonoscopy, and get tested more frequently than average-risk adults.⁶³

Table 19-1. Abdominal Pain

Problem ⁶⁵	Process	Location	Quality	Timing	Aggravating Factors	Relieving Factors	Associated Symptoms and Setting
Gastroesophageal Reflux Disease (GERD) ^{16,66}	Prolonged exposure of esophagus to gastric acid due to impaired esophageal motility or excess relaxations of the lower esophageal sphincter; <i>Helicobacter pylori</i> may be present	Chest or epigastric	Heartburn, regurgitation	After meals, especially spicy foods	Lying down, bending over; physical activity; diseases such as scleroderma, gastroparesis; drugs like nicotine that relax the lower esophageal sphincter	Antacids, proton pump inhibitors; avoiding alcohol, smoking, fatty meals, chocolate, selected drugs such as theophylline, calcium channel blockers	Wheezing, chronic cough, shortness of breath, hoarseness, choking sensation, dysphagia, regurgitation, halitosis, sore throat; increases risk of Barrett esophagus and esophageal cancer
Peptic Ulcer and Dyspepsia ^{67,68}	Mucosal ulcer in stomach or duodenum >5 mm, covered with fibrin, extending through the muscularis mucosa; <i>H. pylori</i> infection present in 90% of peptic ulcers	Epigastric, may radiate straight to the back	Variable; epigastric gnawing or burning (dyspepsia); may also be boring, aching, or hungerlike No symptoms in up to 20%	Intermittent; duodenal ulcer is more likely than gastric ulcer or dyspepsia to cause pain that (1) wakes the patient at night, and (2) occurs intermittently over a few wks, disappears for months, then recurs	Variable	Food and antacids may bring relief (less likely in gastric ulcers)	Nausea, vomiting, belching, bloating; heartburn (more common in duodenal ulcer); weight loss (more common in gastric ulcer); dyspepsia is more common in the young (20–29 yrs), gastric ulcer in those over 50 yrs, and duodenal ulcer in those 30–60 yrs
Gastric Cancer	Adenocarcinoma in 90–95%, either intestinal (older adults) or diffuse (younger adults, worse prognosis)	Increasingly in “cardia” and GE junction; also in distal stomach	Variable	Pain is persistent, slowly progressive; duration of pain is typically shorter than in peptic ulcer	Often food; <i>H. pylori</i> infection	Not relieved by food or antacids	Anorexia, nausea, early satiety, weight loss, and sometimes bleeding; most common in ages 50–70 yrs
Acute Appendicitis ^{11,12}	Acute inflammation of the appendix with distention or obstruction	Poorly localized periumbilical pain, usually migrates to the right lower quadrant	Mild but increasing, possibly cramping Steady and more severe	Continues to worsen until intervention/treatment	Movement or cough	If it subsides temporarily, suspect perforation of the appendix.	Anorexia, nausea, possibly vomiting, which typically follow the onset of pain; low fever
Acute Cholecystitis ⁸	Inflammation of the gallbladder, from persistent obstruction of the cystic duct by gallstone in 90%	Right upper quadrant or epigastric; may radiate to right shoulder or interscapular area	Steady, persistent, aching	Gradual onset; course longer than in biliary colic	Prior history of biliary colic symptoms		Anorexia, nausea, vomiting, fever; no jaundice
Biliary Colic	Intermittent obstruction of the cystic duct by a gallstone	Epigastric or right upper quadrant; may radiate to the right scapula and shoulder	Intermittent pain that resolves	Rapid onset over a few min, lasts one to several hrs and subsides gradually; often recurrent	Large fatty meals		Anorexia, nausea, vomiting,
Acute Pancreatitis ^{3,69}	Intrapancreatic trypsinogen activation to trypsin and other enzymes, resulting in autodigestion and inflammation of the pancreas	Epigastric, may radiate straight to the back or other areas of the abdomen; 20% with severe sequelae of organ failure	Usually steady, progressive, severe	Acute onset, persistent pain	Movement	Hydration, bowel rest	Nausea, vomiting, abdominal distention, 80% with history of alcohol abuse or gallstones

Chronic Pancreatitis	Irreversible destruction of the pancreatic parenchyma from recurrent inflammation	Epigastric, radiating to the back	Longstanding persistent pain	Chronic or recurrent course	Alcohol, medication, frequent attacks of acute pancreatitis	None	Pancreatic enzyme insufficiency, diarrhea with fatty stools (<i>steatorrhea</i>) and diabetes mellitus
Pancreatic Cancer ^{70,71}	Predominantly adenocarcinoma (95%); 5% 5-yr survival	If cancer in body or tail, epigastric, in either upper quadrant, often radiates to the back	Steady, deep, nonspecific	Persistent pain; relentlessly progressive illness	Smoking, chronic pancreatitis	Often intractable	Painless jaundice, anorexia, weight loss; glucose intolerance, depression
Acute Diverticulitis ⁷²	Acute inflammation of colonic diverticula, outpouchings, usually in sigmoid or descending colon	Left lower quadrant, pelvic	May be cramping at first, then steady	Often gradual onset		Analgesia, bowel rest, antibiotics	Fever, diarrhea, urinary symptoms, anorexia
Acute Bowel Obstruction	Obstruction of the bowel lumen, most commonly caused by (1) adhesions or hernias (small bowel), or (2) cancer or strictures (colon)	Generalized abdominal pain, nonspecific, result of distention	Cramping, colicky	Progressive, intermittent	Ingestion of food or liquids	Bowel rest, hydration	No passage of flatus or bowel movement, nausea, vomiting, progressive abdominal distention
Mesenteric Ischemia ^{73,74}	Occlusion of blood flow to small bowel, from arterial or venous thrombosis, cardiac embolus, or hypoperfusion	Vague nonspecific	Pain out of proportion to examination is hallmark of mesenteric ischemia	Usually abrupt in onset, then persistent	Underlying thromboembolic disease, low flow states, hypercoagulable conditions	Volume resuscitation	Vomiting, bloody stool, soft distended abdomen, systemic shock

Table 19-2. Dysphagia

Process and Problem	Timing	Factors That Aggravate	Factors That Relieve	Associated Symptoms and Conditions
Oropharyngeal Dysphagia	Acute or gradual onset and a variable course, depending on the underlying disorder	Attempts to start the swallowing process		Aspiration into the lungs or regurgitation into the nose with attempts to swallow; from motor disorders affecting the pharyngeal muscles such as stroke, bulbar palsy, or other neuromuscular conditions
Esophageal Dysphagia				
<i>Mechanical Narrowing</i>				
Mucosal rings and webs	Intermittent	Solid foods	Regurgitation of the bolus of food	Usually none
Esophageal stricture	Intermittent; may become slowly progressive	Solid foods	Regurgitation of the bolus of food	A long history of heartburn and regurgitation
Esophageal cancer	May be intermittent at first; progressive over months	Solid foods, with progression to liquids	Regurgitation of the bolus of food	Pain in the chest and back and weight loss, especially late in the course of illness
Motor Disorders				
Diffuse esophageal spasm	Intermittent	Solids or liquids	Maneuvers described below; sometimes nitroglycerin	Chest pain that mimics angina pectoris or myocardial infarction and lasts minutes to hours; possibly heartburn
Scleroderma	Intermittent; may progress slowly	Solids or liquids	Repeated swallowing; movements such as straightening the back, raising the arms, or a Valsalva maneuver (straining down against a closed glottis)	Heartburn; other manifestations of scleroderma
Achalasia	Intermittent; may progress	Solids or liquids		Regurgitation, often at night when lying down, with nocturnal cough; possibly chest pain precipitated by eating

Table 19-3. Diarrhea

Problem	Process	Characteristics of Stool	Timing	Associated Symptoms	Setting, Persons at Risk
Acute Diarrhea⁷⁵ (≤14 days)					
<i>Secretory Infection (Noninflammatory)</i>	Infection by viruses, preformed bacterial toxins (such as <i>Staphylococcus aureus</i> , <i>Bacillus cereus</i> , <i>Clostridium perfringens</i> , toxigenic <i>Escherichia coli</i> , <i>Vibrio cholerae</i>), cryptosporidium, <i>Giardia lamblia</i> , rotavirus	Watery, without blood, pus, or mucus	Duration of a few days, possibly longer; lactase deficiency may lead to a longer course	Nausea, vomiting, periumbilical cramping pain; temperature normal or slightly elevated	Often travel, a common food source, or an epidemic
<i>Inflammatory Infection</i>	Colonization or invasion of intestinal mucosa (nontyphoid <i>Salmonella</i> , <i>Shigella</i> , <i>Yersinia</i> , <i>Campylobacter</i> , enteropathic <i>E. coli</i> , <i>Entamoeba histolytica</i> , <i>C. difficile</i>)	Loose to watery, often with blood, pus, or mucus	An acute illness of varying duration	Lower abdominal cramping pain and often rectal urgency, tenesmus; fever	Travel, contaminated food or water; frequent anal intercourse
Drug-Induced Diarrhea	Action of many drugs, such as magnesium-containing antacids, antibiotics, antineoplastic agents, and laxatives	Loose to watery	Acute, recurrent, or chronic	Possibly nausea; usually little if any pain	Prescribed or over-the-counter medications
Chronic Diarrhea (≥30 days)					
<i>Diarrheal Syndrome</i>					
Irritable bowel syndrome ¹⁴	Altered motility or secretion from luminal and mucosal irritants that change mucosal permeability, immune activation, and colonic transit, including mal-digested carbohydrates, fats, excess bile acids, gluten intolerance, enteroendocrine signaling, and changes in microbiomes	Loose; ~50% with mucus; small to moderate volume. Small, hard stools with constipation. May be mixed pattern.	Worse in the morning; rarely at night.	Crampy lower abdominal pain, abdominal distention, flatulence, nausea; urgency, pain relieved with defecation	Young and middle-aged adults, especially women

Fecal impaction/motility disorders	Partial obstruction by impacted stool only allowing passage of loose feces	Loose, small volume	Variable	Crampy abdominal pain, incomplete evacuation	Older adults immobilized and institutionalized patients; ensues from selected medications
Cancer of the sigmoid colon	Partial obstruction by a malignant neoplasm	May be blood-streaked	Variable	Change in usual bowel habits, crampy lower abdominal pain, constipation	Middle-aged and older adults, especially older than 55 yrs
<i>Inflammatory Bowel Disease</i>					
Ulcerative colitis	Mucosal inflammation typically extending proximally from the rectum (<i>proctitis</i>) to varying lengths of the colon (<i>colitis to pancolitis</i>), with microulcerations and, if chronic, inflammatory polyps	Frequent, watery, bloody	Onset typically abrupt; often recurrent, persisting, and may awaken at night	Cramping, with urgency, tenesmus; fever, fatigue, weakness; abdominal pain if complicated by toxic megacolon; may include episcleritis, uveitis, arthritis, erythema nodosum	Often young adults, Ashkenazi Jewish descendants; linked to altered CD4+ T-cell Th2 response; increases risk of colon cancer
Crohn disease of the small bowel (<i>regional enteritis</i>) or colon (<i>granulomatous colitis</i>)	Chronic transmural inflammation of the bowel wall, with skip pattern involving the terminal ileum and/or proximal colon (and rectal sparing); may cause strictures	Small, soft to loose or watery, with bleeding if colitis, obstructive symptoms, if enteritis	More insidious onset; chronic or recurrent	Crampy periumbilical, right lower quadrant (<i>enteritis</i>) or diffuse (<i>colitis</i>) pain, with anorexia, fever, and/or weight loss; perianal or perirectal abscesses and fistulas; may cause small or large bowel obstruction	Often teens or young adults, but also adults of middle age; more common in Ashkenazi Jewish descendants; linked to altered CD4+ T-cell helper Th1 and 17 response; increases risk of colon cancer

Voluminous Diarrhea

Malabsorption syndrome	Defective membrane transport or absorption of intestinal epithelium (Crohn, celiac disease, surgical resection); impaired luminal digestion (pancreatic insufficiency); epithelial defects at brush border (lactose intolerance)	Typically, bulky, soft, light yellow to gray, mushy, greasy or oily, and sometimes frothy; particularly foul-smelling; usually floats in toilet (<i>steatorrhea</i>)	Onset of illness typically insidious	Anorexia, weight loss, fatigue, abdominal distention, often crampy lower abdominal pain. Symptoms of nutritional deficiencies such as bleeding (vitamin K), bone pain and fractures (vitamin D), glossitis (vitamin B), and edema (protein)	Variable, depending on cause
Osmotic diarrhea					
■ Lactose intolerance	Intestinal lactase deficiency	Watery diarrhea of large volume	Follows the ingestion of milk and milk products; relieved by fasting	Crampy abdominal pain, abdominal distention, flatulence	In >50% of African Americans, Asians, Native Americans, Hispanics; in 5–20% of Caucasians
■ Abuse of osmotic purgatives	Laxative habit, often surreptitious	Watery diarrhea of large volume	Variable	Often none	Persons with anorexia nervosa or bulimia nervosa
Secretory diarrhea	Variable: bacterial infection, secreting villous adenoma, fat or bile salt malabsorption, hormone-mediated conditions (gastrin in <i>Zollinger–Ellison syndrome</i> , vasoactive intestinal peptide)	Watery diarrhea of large volume	Variable	Weight loss, dehydration, nausea, vomiting, and cramping abdominal pain	Variable depending on cause

Table 19-4. Constipation

Problem	Process	Associated Symptoms and Setting
Life Activities and Habits		

<i>Inadequate Time or Setting for the Defecation Reflex</i>	Ignoring the sensation of a full rectum inhibits the defecation reflex	Hectic schedules, unfamiliar surroundings, bed rest
<i>False Expectations of Bowel Habits</i>	Expectations of “regularity” or more frequent stools than a person’s norm	Beliefs, treatments, and advertisements that promote the use of laxatives
<i>Diet Deficient in Fiber</i>	Decreased fecal bulk	Other factors such as debilitation and constipating drugs may contribute
Irritable Bowel Syndrome¹⁴	Functional change in frequency or form of bowel movement without known pathology; possibly from change in intestinal bacteria.	Three patterns: diarrhea—predominant, constipation—predominant, or mixed. Symptoms present ≥6 mo and abdominal pain for ≥3 mo plus at least 2 of 3 features (improvement with defecation; onset with change in stool frequency; onset with change in stool form and appearance)
Mechanical Obstruction		
<i>Cancer of the Rectum or Sigmoid Colon</i>	Progressive narrowing of the bowel lumen from adenocarcinoma	Change in bowel habits; often diarrhea, abdominal pain, bleeding, occult blood in stool; in rectal cancer, tenesmus and pencil-shaped stools; weight loss
<i>Fecal Impaction</i>	A large, firm, immovable fecal mass, most often in the rectum	Rectal fullness, abdominal pain, and diarrhea around the impaction; common in debilitated, bedridden, and often older adults and institutionalized patients
<i>Other Obstructing Lesions (such as diverticulitis, volvulus, intussusception, or hernia)</i>	Narrowing or complete obstruction of the bowel	Colicky abdominal pain, abdominal distention, and in intussusception, often “currant jelly” stools (red blood and mucus)
Painful Anal Lesions	Pain may cause spasm of the external sphincter and voluntary inhibition of the defecation reflex.	Anal fissures, painful hemorrhoids, perirectal abscesses
Drugs	A variety of mechanisms	Opiates, anticholinergics, antacids containing calcium or aluminum,

		and many others
Depression	A disorder of mood	Fatigue, anhedonia, sleep disturbance, weight loss
Neurologic Disorders	Interference with the autonomic innervation of the bowel	Spinal cord injuries, multiple sclerosis, Hirschsprung disease, and other conditions
Metabolic Conditions	Interference with bowel motility	Pregnancy, hypothyroidism, hypercalcemia

Table 19-5. Black and Bloody Stool

Problem	Selected Causes	Associated Symptoms and Setting
Melena Refers to passage of black tarry stool Fecal blood tests are positive Involves loss ≥ 60 mL of blood into the gastrointestinal tract (less in children), usually from the esophagus, stomach, or duodenum with transit time of 7–14 hrs Less commonly, if slow transit, blood loss originates in the jejunum, ileum, or ascending colon In infants, melena may result from swallowing blood during the birth	Gastritis, gastroesophageal reflux disease, peptic ulcer (gastric or duodenal) Gastritis or stress ulcers Esophageal or gastric varices Reflux esophagitis, Mallory–Weiss tear in esophageal mucosa due to retching and vomiting	Usually epigastric discomfort from heartburn, dysmotility; if peptic ulcer, pain after meals (delay of 2–3 hrs if duodenal ulcer; may be asymptomatic) Recent ingestion of alcohol, aspirin, or other anti-inflammatory drugs; recent bodily trauma, severe burns, surgery, or increased intracranial pressure Cirrhosis of the liver or other causes of portal hypertension Retching, vomiting, often recent ingestion of alcohol
Black Stool Black stool from other causes with negative fecal blood tests; stool change has no pathologic significance	Ingestion of iron, bismuth salts, licorice, or even chocolate cookies	Asymptomatic
Stool with Red Blood		

(Hematochezia) Usually originates in the colon, rectum, or anus; much less frequently from the jejunum or ileum Upper gastrointestinal hemorrhage may also cause red stool, usually with large blood loss ≥ 1 L Rapid transit leaves insufficient time for the blood to turn black from oxidation of iron in hemoglobin	Colon cancer	Often a change in bowel habits, weight loss
	Hyperplasia or adenomatous polyps	Often no other symptoms
	Diverticula of the colon	Often no symptoms unless inflammation causes diverticulitis
	Inflammatory conditions of the colon and rectum	See Table 19-3 , Diarrhea, pp. 659–661
	Ulcerative colitis, Crohn disease	See Table 19-3 , Diarrhea, pp. 659–661
	Infectious diarrhea	Rectal urgency, tenesmus (see Table 19-3 , Diarrhea, pp. 659–661)
	Proctitis (various causes including anal intercourse)	
	Ischemic colitis	Lower abdominal pain sometimes fever or shock in older adults; abdomen typically soft to palpation
	Hemorrhoids	Blood on the toilet paper, on the surface of the stool, or dripping into the toilet, typically painless
	Anal fissure	Blood on the toilet paper or on the surface of the stool; anal pain with defecation
Reddish but Nonbloody Stool	Ingestion of beets	Pink urine, which usually precedes the reddish stool; from poor metabolism of betacyanin

Table 19-6. Urinary Frequency, Nocturia, and Polyuria

Problem	Mechanisms	Selected Causes	Associated Symptoms
Frequency	Decreased bladder capacity		
	Increased bladder sensitivity to stretch because of inflammation	Infection, stones, tumor, or foreign body in the bladder	Burning on urination, urinary urgency, sometimes gross hematuria

Decreased elasticity of the bladder wall	Infiltration by scar tissue or tumor	Symptoms of associated inflammation (see above) are common
Decreased cortical inhibition of bladder contractions	Motor disorders of the central nervous system, such as a stroke	Urinary urgency; neurologic symptoms such as weakness and paralysis
Impaired bladder emptying with residual urine in the bladder		
Partial mechanical obstruction of the bladder neck or proximal urethra	Most commonly, benign prostatic hyperplasia; also urethral stricture and other obstructive lesions of the bladder or prostate	Prior obstructive symptoms: hesitancy in starting the urinary stream, straining to void, reduced size and force of the stream, and dribbling during or at the end of urination
Loss of S2–S4 innervation to the bladder	Neurologic disease affecting the sacral nerves or nerve roots (e.g., diabetic neuropathy)	Weakness or sensory defects

Nocturia

With High Volumes

Most types of polyuria (see p. 665)		
Decreased concentrating ability of the kidney with loss of the normal drop in nocturnal urine output	Chronic renal insufficiency due to a number of diseases	Possibly other symptoms of renal insufficiency
Excessive fluid intake before bedtime	Habit, especially involving alcohol and coffee	
Fluid-retaining, edematous states. Daytime accumulation of dependent edema that is excreted at	Heart failure, nephrotic syndrome, hepatic cirrhosis with ascites, chronic venous insufficiency	Edema and other symptoms of the underlying disorder; urinary output during the day may be reduced as fluid accumulates in the

	night when the patient is supine		body tissues (see Table 17-1 , Peripheral Causes of Edema, p. 583)
<i>With Low Volumes</i>	Urinary frequency		
	Voiding while up at night without a real urge, a “pseudofrequency”	Insomnia	Variable
Polyuria	Deficiency of antidiuretic hormone (diabetes insipidus)	A disorder of the posterior pituitary and hypothalamus	Thirst and polydipsia, often severe and persistent; nocturia
	Renal unresponsiveness to antidiuretic hormone (nephrogenic diabetes insipidus)	A number of kidney diseases, including hypercalcemic and hypokalemic nephropathy; drug toxicity (e.g., from lithium)	Thirst and polydipsia, often severe and persistent; nocturia
	Solute diuresis		
	Electrolytes, such as sodium salts	Large saline infusions, potent diuretics, certain kidney diseases	Variable
	Nonelectrolytes, such as glucose	Uncontrolled diabetes mellitus	Thirst, polydipsia, and nocturia
	Excessive water intake	Primary polydipsia	Polydipsia tends to be episodic; thirst may not be present; nocturia is usually absent

Table 19-7. Urinary Incontinence^a

Problem	Mechanisms	Symptoms	Physical Signs
Stress Incontinence	In women, pelvic floor weakness and	Momentary leakage of small amounts of	Stress incontinence may be

<p>The urethral sphincter is weakened so that transient increases in intraabdominal pressure raise the bladder pressure to levels that exceed urethral resistance.</p>	<p>inadequate muscular and ligamentous support of the bladder neck and proximal urethra change the angle between the bladder and the urethra (see Chapter 21, Female Genitalia, pp. 700–701). Causes include childbirth and surgery. Local conditions affecting the internal urethral sphincter, such as postmenopausal atrophy of the mucosa and urethral infection, may also contribute.</p>	<p>urine with coughing, laughing, and sneezing while the person is in an upright position. Urine loss is unrelated to a conscious urge to urinate.</p>	<p>demonstrable, especially if the patient is examined before voiding and in a standing position. Atrophic vaginitis may be evident. Bladder distention is absent.</p>
	<p>In men, stress incontinence may follow prostate surgery.</p>		

Urge Incontinence

<p>Detrusor contractions are stronger than normal and overcome the normal urethral resistance. The bladder is typically small.</p>	<p>Decreased cortical inhibition of detrusor contractions from stroke, brain tumor, dementia, and lesions of the spinal cord above the sacral level.</p>	<p>Involuntary urine loss preceded by an urge to void. The volume tends to be moderate.</p>	<p>The small bladder is not detectable on abdominal examination.</p>
	<p>Hyperexcitability of sensory pathways, as in bladder infections, tumors, and fecal impaction.</p>	<p>Urgency, frequency, and nocturia with small to moderate volumes. If acute inflammation is present, pain on urination.</p>	<p>When cortical inhibition is decreased, mental deficits or motor signs of central nervous system disease are often present.</p>
	<p>Deconditioning of voiding reflexes, as in frequent voluntary voiding at low bladder volumes.</p>	<p>Possibly “pseudo-stress incontinence”—voiding 10–20 sec after stresses such</p>	<p>When sensory pathways are hyperexcitable, signs of local pelvic problems or a fecal</p>

		as a change of position, going up- or downstairs, and possibly coughing, laughing, or sneezing.	impaction may be present.
<hr/>			
Overflow Incontinence			
Detrusor contractions are insufficient to overcome urethral resistance, causing urinary retention. The bladder is typically flaccid and large, even after an effort to void.	Obstruction of the bladder outlet, as in benign prostatic hyperplasia or tumor. Weakness of the detrusor muscle associated with peripheral nerve disease at S2–S4 level. Impaired bladder sensation that interrupts the reflex arc, as in diabetic neuropathy.	When intravesicular pressure overcomes urethral resistance, continuous dripping or dribbling incontinence ensues. Decreased force of the urinary stream. Prior symptoms of partial urinary obstruction or other symptoms of peripheral nerve disease may be present.	Examination often reveals an enlarged, sometimes tender, bladder. Other signs include prostatic enlargement, motor signs of peripheral nerve disease, a decrease in sensation (including perineal sensation), and diminished to absent reflexes.
<hr/>			
Functional Incontinence			
The patient is functionally unable to reach the toilet in time because of impaired health or environmental conditions.	Problems in mobility resulting from weakness, arthritis, poor vision, or other conditions. Environmental factors such as an unfamiliar setting, distant bathroom facilities, bed rails, or physical restraints.	Incontinence on the way to the toilet or only in the early morning.	The bladder is not detectable on examination. Look for physical or environmental clues as the likely cause.
<hr/>			
Incontinence Secondary to Medications			
Drugs may contribute to any type of incontinence listed.	Sedatives, antipsychotics, anticholinergics, sympathetic blockers, and potent diuretics.	Variable. A careful history and chart review are important.	Variable.
<hr/>			

^aPatients may have more than one kind of incontinence.

Table 19-8. Localized Bulges in the Abdominal Wall

Localized bulges in the abdominal wall include *ventral hernias* (defects in the wall through which tissue protrudes) and subcutaneous tumors such as *lipomas*. The more common ventral hernias are umbilical, incisional, and epigastric. Hernias and diastasis recti usually become more evident when the patient is supine and raises the head and shoulders.



Umbilical Hernia

A protrusion through a defective umbilical ring. When present in infants, it usually closes spontaneously within 1–2 yrs.



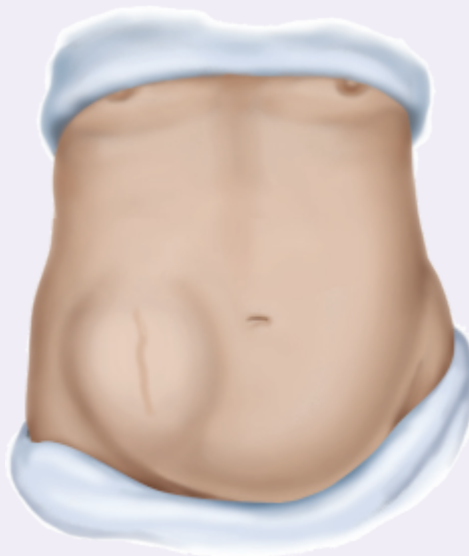

Incisional Hernia

This is a protrusion through an operative scar. Palpate to detect the length and width of the defect in the abdominal wall. A small defect, through which a large hernia has passed, has a greater risk for complications than a large defect.

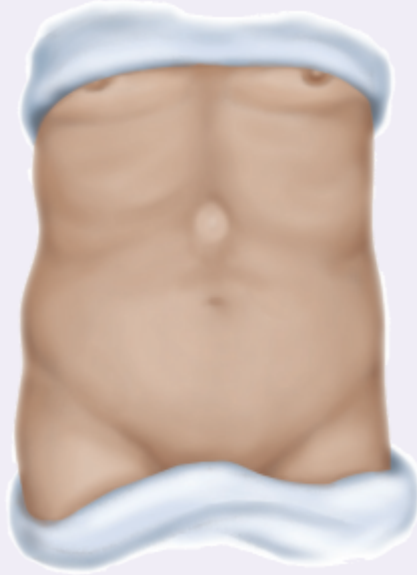

Epigastric Hernia

A small midline protrusion through a defect in the linea alba occurs between the xiphoid process and the umbilicus. With the patient coughing or performing a Valsalva maneuver, palpate by running your fingerpad down the linea alba.

Diastasis Recti

Separation of the two rectus abdominis muscles, through which abdominal contents form a midline ridge typically extending from the xiphoid to the umbilicus and seen only when the patient raises the head and shoulders. Often present in patients with repeated pregnancies, obesity, and chronic lung disease. It is clinically benign.



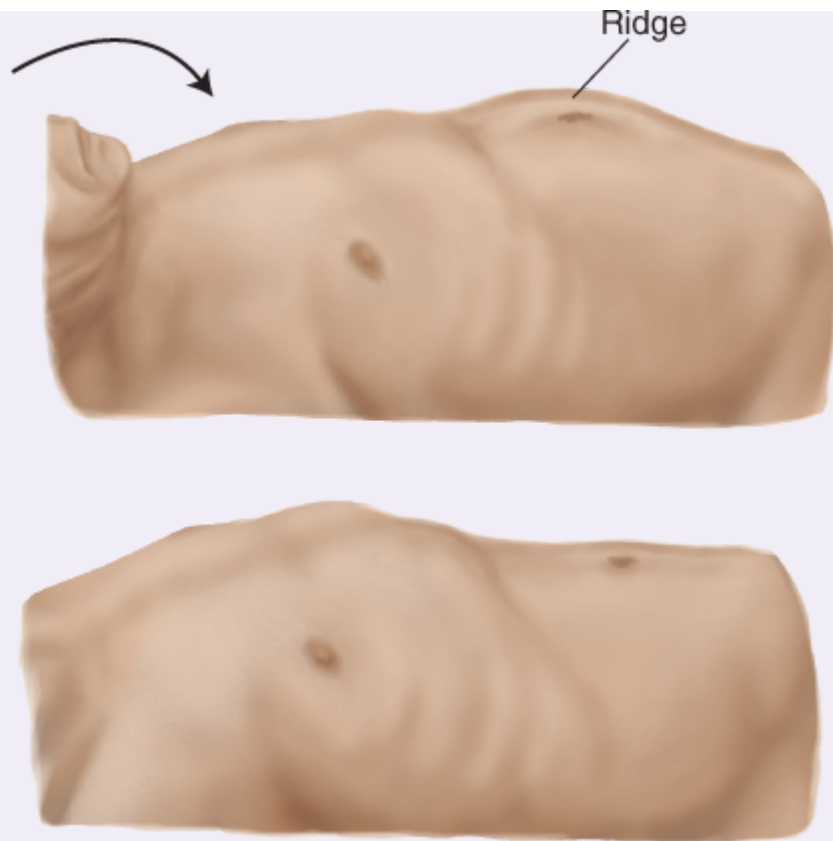

Lipoma

Common, benign, fatty tumors usually in the subcutaneous tissues almost anywhere in the body, including the abdominal wall. Small or large, they are usually soft and often lobulated. Press your finger down on the edge of a lipoma. The tumor typically slips out from under your finger and is well demarcated, nonreducible, and usually nontender.



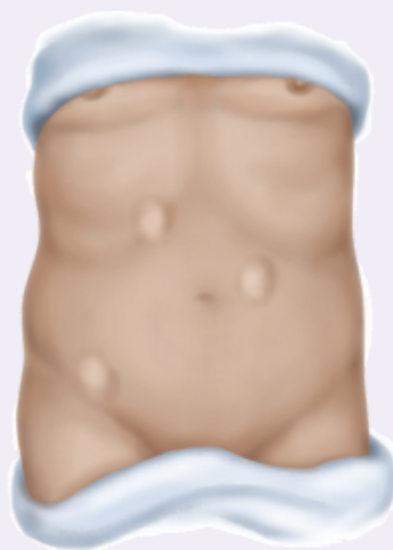

Table 19-9. Protuberant Abdomens



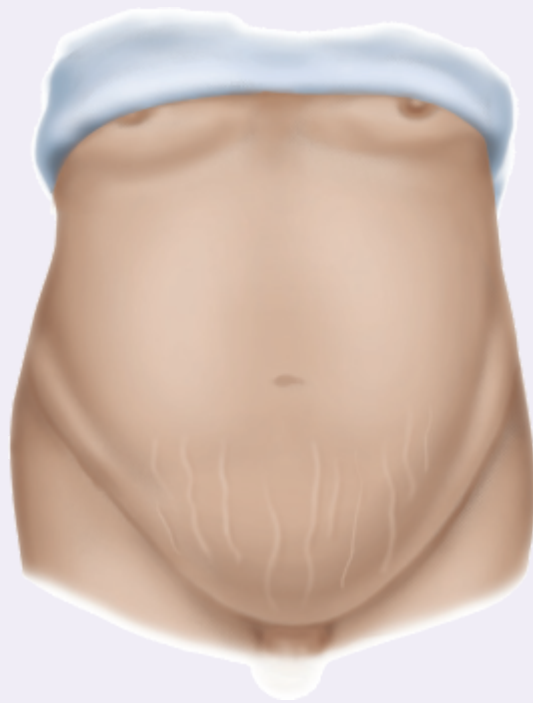

Fat

Fat is the most common cause of a protuberant abdomen. Fat thickens the abdominal wall, the mesentery, and omentum. The umbilicus may appear sunken. A *pannus*, or apron of fatty tissue, may extend below the inguinal ligaments. Lift it to look for inflammation in the skin folds or even for a hidden hernia.



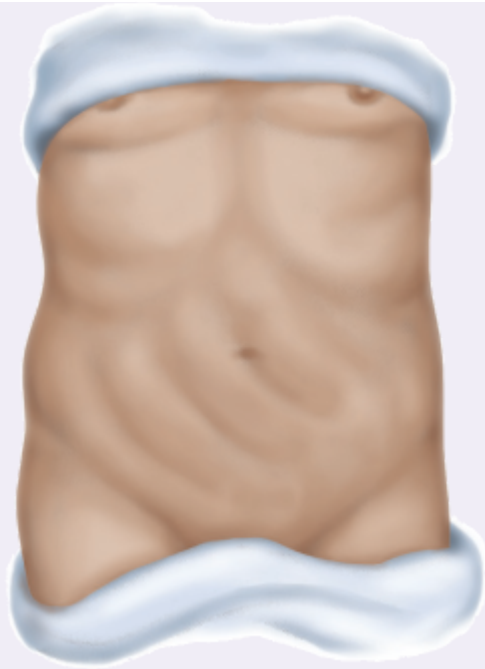

Gas

Gaseous distention may be localized or generalized. It causes a tympanitic percussion note. Selected foods may cause mild distention from increased intestinal gas production. More serious causes are intestinal obstruction and adynamic (paralytic) ileus. Note the location of the distention. Distention is more marked in obstruction in the colon than in the small bowel.



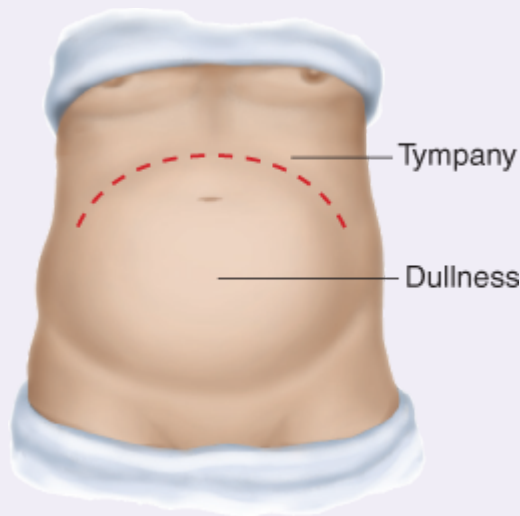

Tumor

A large solid tumor, usually rising out of the pelvis, is dull to percussion. Air-filled bowel is displaced to the periphery. Causes include ovarian tumors and uterine fibroids. Occasionally, a markedly distended bladder is mistaken for such a tumor.



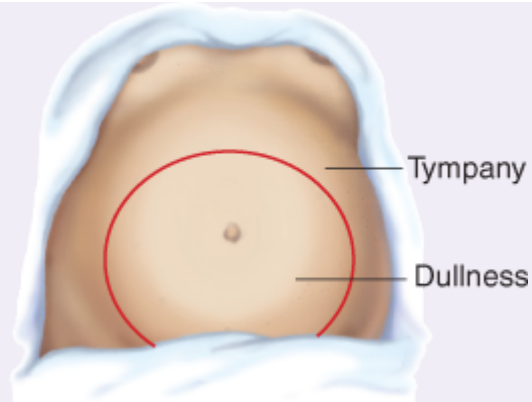

Pregnancy

Pregnancy is a common pelvic “mass.” Listen for the fetal heart (see p. 1093).



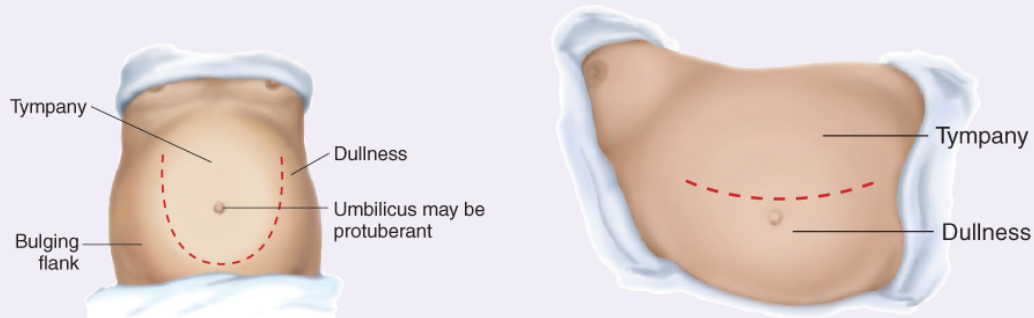

Ascitic Fluid

Ascitic fluid seeks the lowest point in the abdomen, producing bulging flanks that are dull to percussion. The umbilicus may protrude. Turn the patient onto one side to detect the shift in position of the fluid level (shifting dullness). (See pp. 646–647 for the assessment of ascites.)

Table 19-10. Sounds in the Abdomen



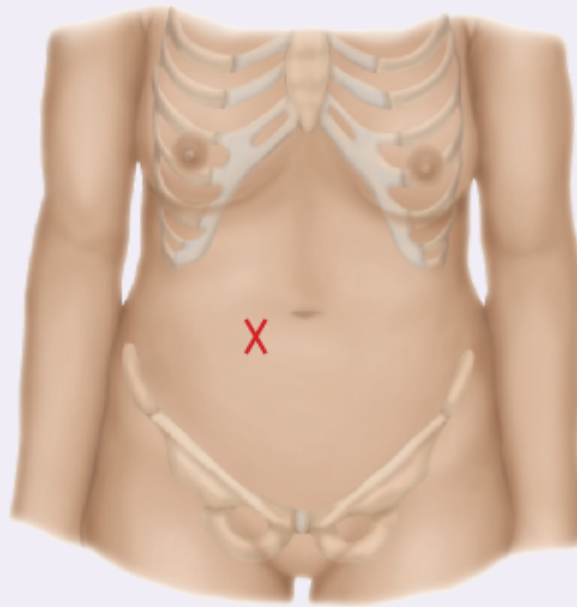

Bowel Sounds

Bowel sounds may be:

- *Increased*, as in diarrhea or early intestinal obstruction
- *Decreased*, then absent, as in *adynamic ileus* and *peritonitis*. Before deciding that bowel sounds are absent, sit down and listen where shown for 2 min or longer.



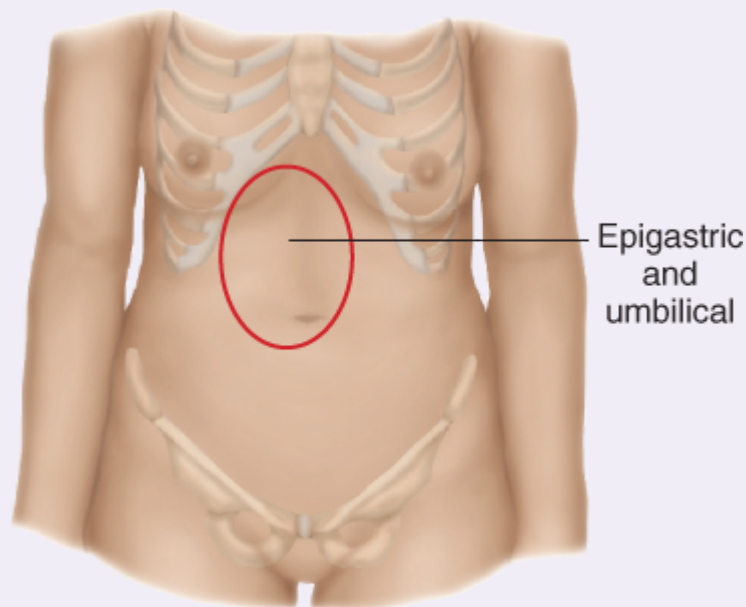

Venous Hum

A venous hum is a rare soft humming noise with both systolic and diastolic components. It points to increased collateral circulation between portal and systemic venous systems, as in hepatic cirrhosis.



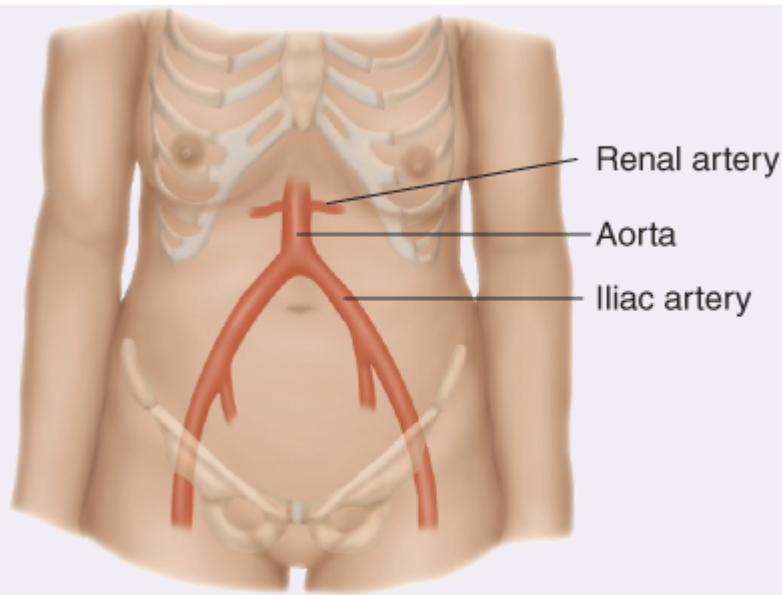

Bruits

A *hepatic bruit* suggests carcinoma of the liver or cirrhosis. *Arterial bruits* with both systolic and diastolic components suggest partial occlusion of the aorta or large arteries. Such bruits in the epigastrium are suspicious for renal artery stenosis or renovascular hypertension.

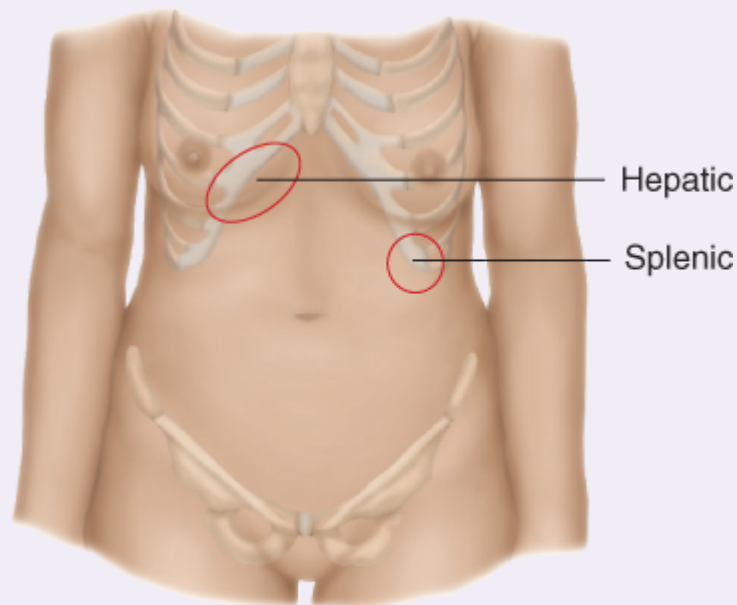

Friction Rubs

Friction rubs are grating sounds with respiratory variation. They indicate inflammation of the peritoneal surface of an organ, as in liver cancer, chlamydial or gonococcal perihepatitis, recent liver biopsy, or splenic infarct. When a systolic bruit accompanies a hepatic friction rub, suspect carcinoma of the liver.

Table 19-11. Tender Abdomens

Abdominal Wall Tenderness



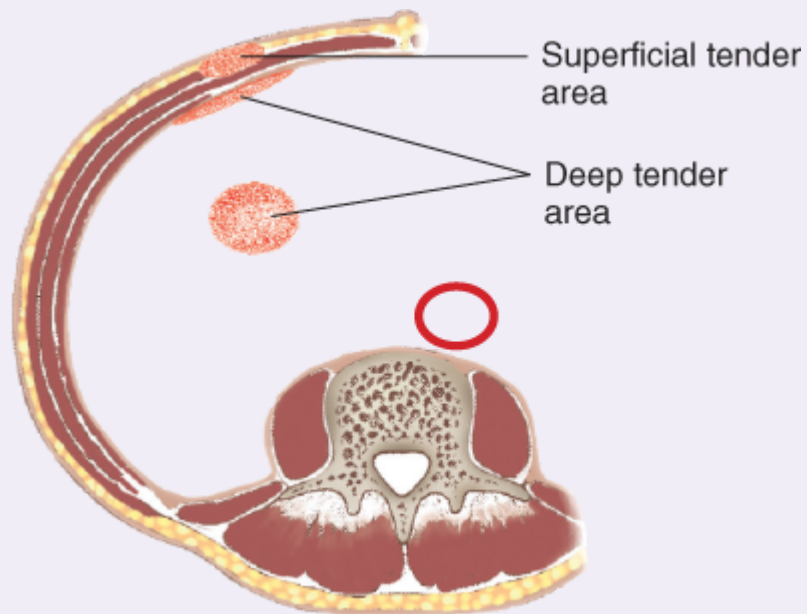

Tenderness may originate in the abdominal wall. When the patient raises the head and shoulders, this tenderness persists, whereas tenderness from a deeper lesion (protected by the tightened muscles) decreases.

Tenderness from Disease in the Chest and Pelvis

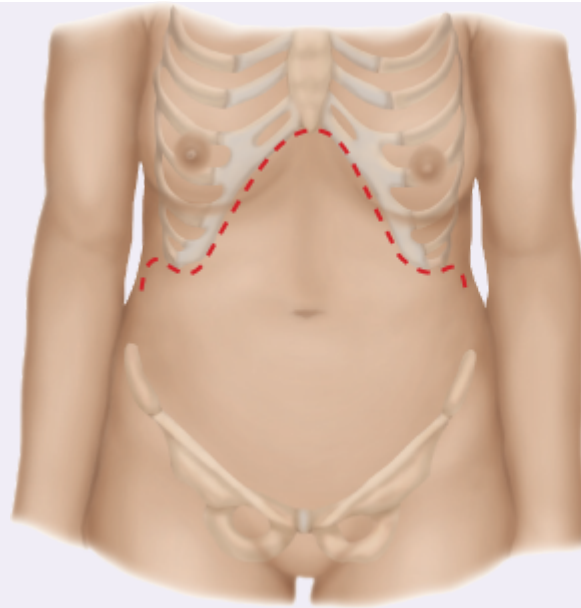

Unilateral or bilateral, upper or lower abdomen

Acute Pleurisy

Abdominal pain and tenderness may result from acute pleural inflammation. When unilateral, it can mimic acute cholecystitis or appendicitis. Rebound tenderness and rigidity are less common; chest signs are usually present.

Visceral Tenderness



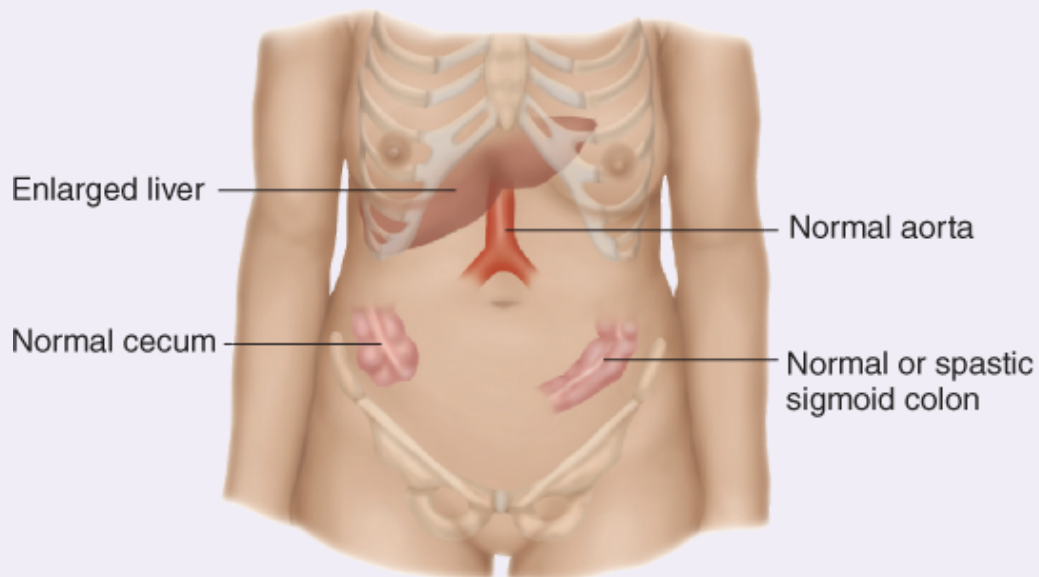

The structures shown may be tender to deep palpation. Usually the discomfort is dull with no muscular rigidity or rebound tenderness. A reassuring explanation to the patient may prove helpful.

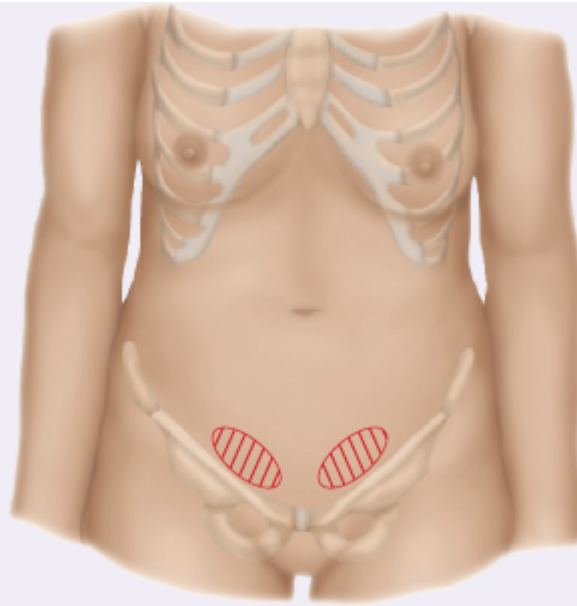

Acute Salpingitis

Frequently bilateral, the tenderness of acute salpingitis (inflammation of the fallopian tubes) is usually maximal just above the inguinal ligaments. Rebound tenderness and rigidity may be present. On pelvic examination, motion of the cervix and uterus causes pain.

Tenderness of Peritoneal Inflammation

Tenderness associated with peritoneal inflammation is more severe than visceral tenderness. Muscular rigidity and rebound tenderness are frequently but not necessarily present. Generalized peritonitis causes exquisite tenderness throughout the abdomen, together with board-like muscular rigidity. These signs on palpation, especially abdominal rigidity, double the likelihood of peritonitis.^{39,76} Local causes of peritoneal inflammation include:



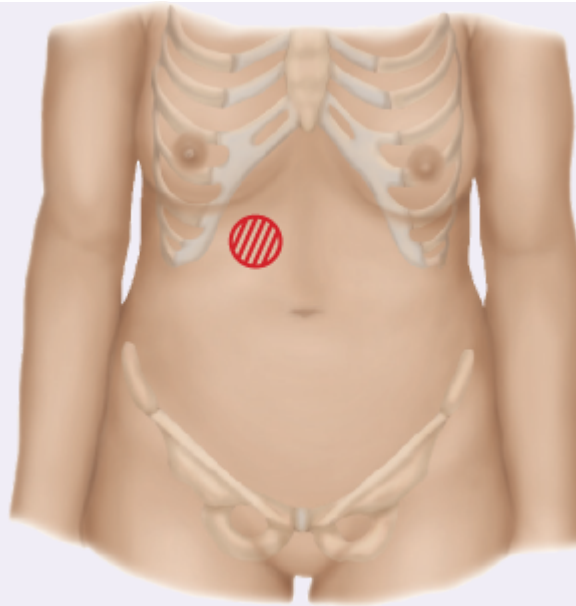

Acute Cholecystitis⁸

Signs are maximal in the right upper quadrant. Check for Murphy sign (see p. 648).



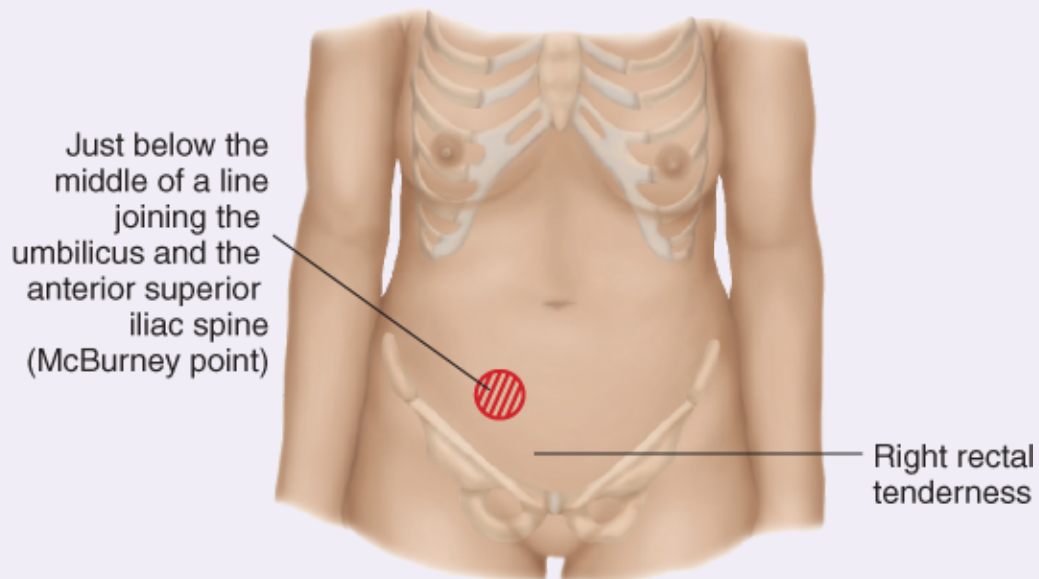

Acute Appendicitis^{11,12}

Right lower quadrant signs are typical of acute appendicitis but may be absent early in the course. The typical area of tenderness, McBurney point, is illustrated. Examine other areas of the right lower quadrant as well as the right flank.



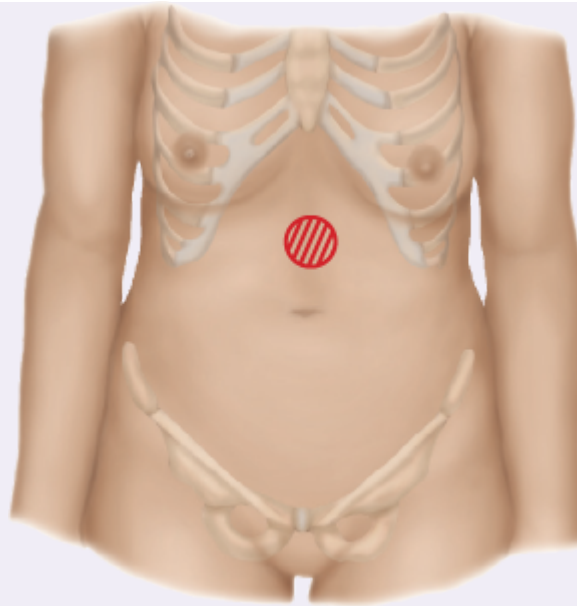

Acute Pancreatitis

In acute pancreatitis, epigastric tenderness and rebound tenderness and localized guarding are usually present, but the abdominal wall may be soft.

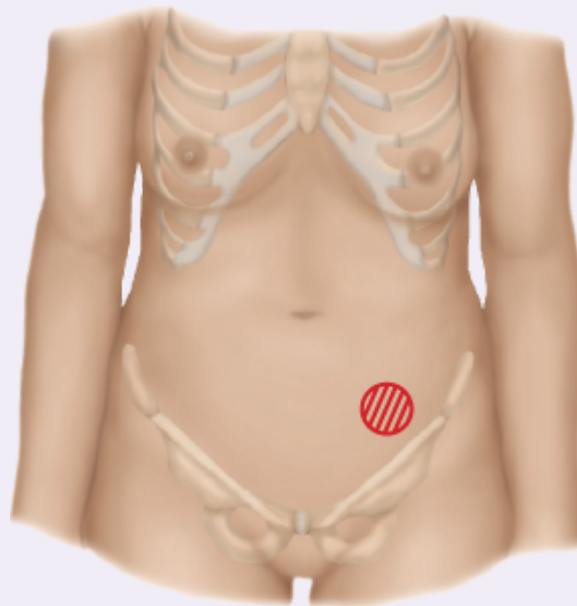

Acute Diverticulitis

Acute diverticulitis is a confined inflammatory process, usually in the left lower quadrant, that involves the sigmoid colon. If the sigmoid colon is redundant there may be suprapubic or right-sided pain. Look for localized peritoneal signs and a tender underlying mass. Microperforation, abscess, and obstruction may ensue.

Table 19-12. Liver Enlargement: Apparent and Real

A palpable liver does not necessarily indicate hepatomegaly (an enlarged liver), but more often results from a change in consistency—from the normal softness to an abnormal firmness or hardness, as in cirrhosis. Clinical estimates of liver size should be based on both percussion and palpation, although even these techniques are imperfect compared to ultrasound.



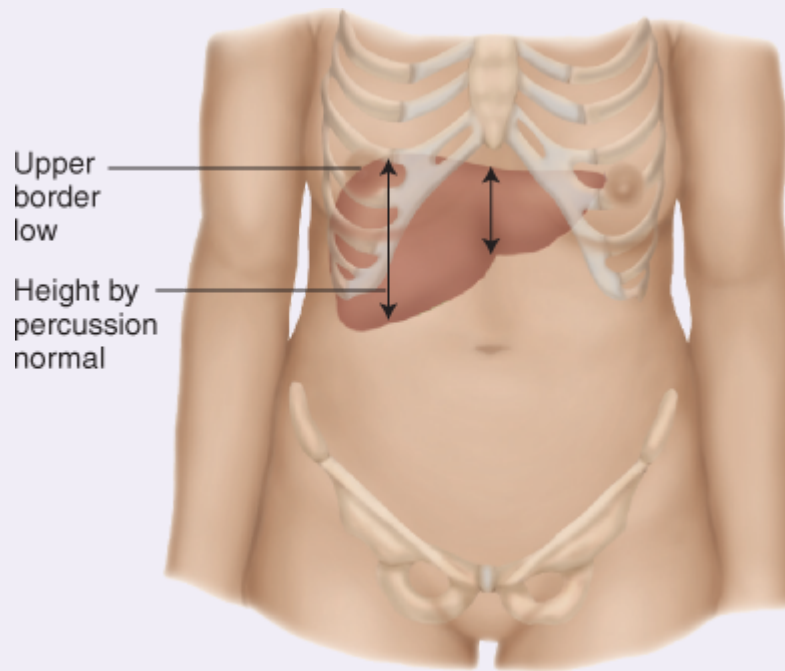

Downward Displacement of the Liver by a Low Diaphragm

This finding is common when the diaphragm is flattened and low, as in COPD. The liver edge may be palpable well below the costal margin. Percussion, however, reveals a low upper edge, and the vertical span of the liver is normal.



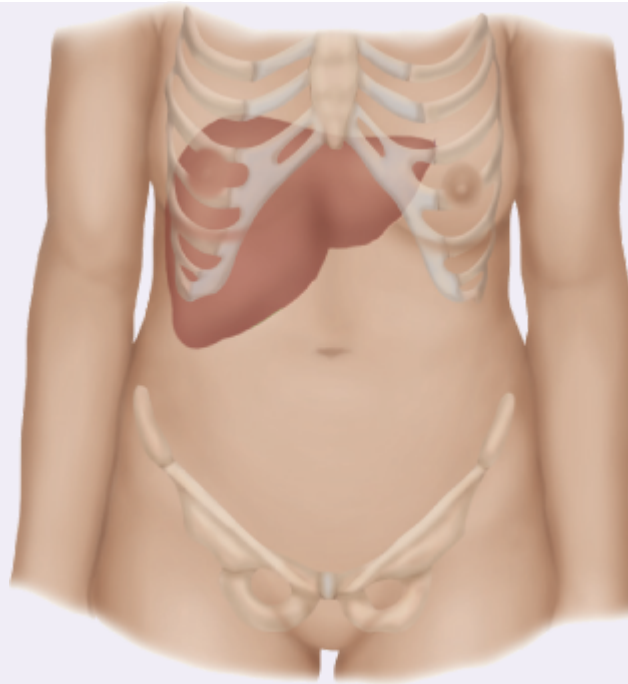

Smooth Large Liver

Cirrhosis may produce an enlarged liver with a firm, *nontender* edge. The cirrhotic liver may also be scarred and contracted. Many other diseases may produce similar findings such as hemochromatosis, amyloidosis, and lymphoma. An enlarged liver with a smooth, *tender* edge suggests inflammation, as in hepatitis, or venous congestion, seen in right-sided heart failure.

Elongated
right lobe



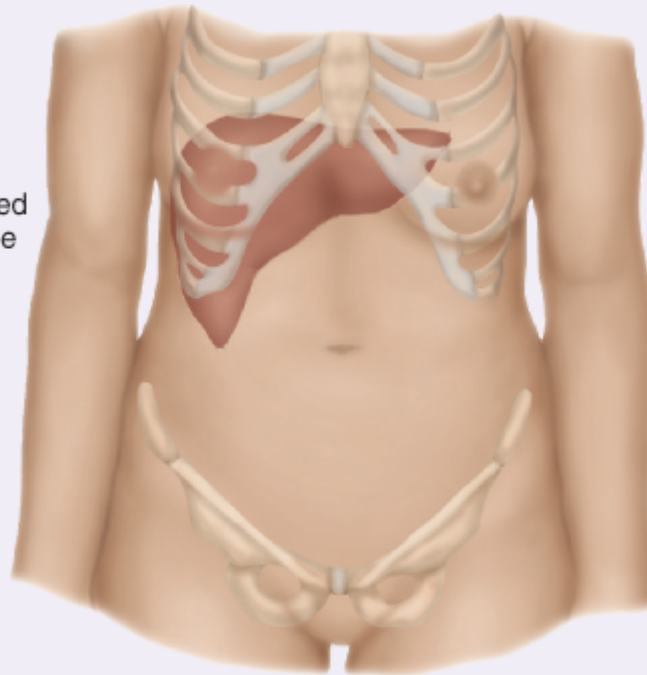

Normal Variations in Liver Shape

In some individuals the right lobe of the liver may be elongated and easily palpable as it projects downward toward the iliac crest. Such an elongation, sometimes called *Riedel lobe*, represents a variation in shape, not an increase in liver volume or size.



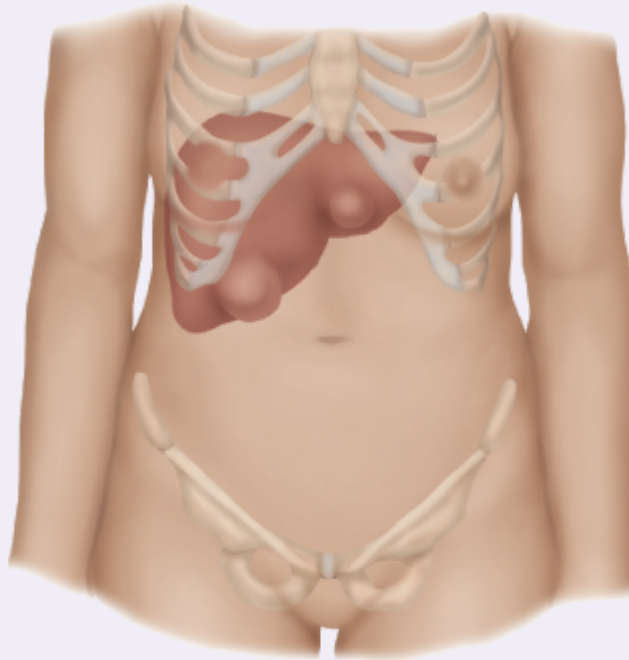

Irregular Large Liver

An enlarged liver that is firm or hard with an irregular edge or surface suggests hepatocellular carcinoma. There may be one or more nodules. The liver may or may not be tender.

REFERENCES

1. Rui P, Okeyode T. National Ambulatory Medical Care Survey: 2015 State and National Summary Tables. Available at http://www.cdc.gov/nchs/ahcd/ahcd_products.htm. Accessed July 7, 2018.
2. Rui P, Kang K. National Hospital Ambulatory Medical Care Survey: 2015 Emergency Department Summary Tables. Available at http://www.cdc.gov/nchs/data/ahcd/nhamcs_emergency/2015_ed_web_tables.pdf. Accessed July 7, 2018.
3. Schneider L, Büchler MW, Werner J. Acute pancreatitis with an emphasis on infection. *Infect Dis Clin North Am*. 2010;24(4):921–941,viii.
4. Natesan S, Lee J, Volkamer H, et al. Evidence-based medicine approach to abdominal pain. *Emerg Med Clin North Am*. 2016;34(2):165–190.

5. Drossman DA, Hasler WL. Rome IV-functional GI disorders: disorders of gut-brain interaction. *Gastroenterology*. 2016;150(6):1257–1261.
6. Ranji SR, Goldman LE, Simel DL, et al. Do opiates affect the clinical evaluation of patients with acute abdominal pain? *JAMA*. 2006;296(14):1764–1774.
7. Peterson MC, Holbrook JH, Von Hales D, et al. Contributions of the history, physical examination, and laboratory investigation in making medical diagnoses. *West J Med*. 1992;156(2):163–165.
8. Strasberg S. Clinical practice. Acute calculus cholecystitis. *N Engl J Med*. 2008;358(26):2804–2811.
9. Fletcher KC, Goutte M, Slaughter JC, et al. Significance and degree of reflux in patients with primary extraesophageal symptoms. *Laryngoscope*. 2011;121(12):2561–2565.
10. Shaheen NJ, Weinberg DS, Denberg TD. Upper endoscopy for gastroesophageal reflux disease: best practice advice from the clinical guidelines committee of the American College of Physicians. *Ann Intern Med*. 2012;157(11):808–816.
11. Howell JM, Eddy OL, Lukens TW, et al. Clinical policy: critical issues in the evaluation and management of emergency department patients with suspected appendicitis. *Ann Emerg Med*. 2010;55(1):71–116.
12. Andersson RE. The natural history and traditional management of appendicitis revisited: spontaneous resolution and predominance of prehospital perforations imply that a correct diagnosis is more important than an early diagnosis. *World J Surg*. 2007;31(1):86–92.
13. Andersson RE. Meta-analysis of the clinical and laboratory diagnosis of appendicitis. *Br J Surg*. 2004;91(1):28–37.
14. Camilleri M. Peripheral mechanisms in irritable bowel syndrome. *N Engl J Med*. 2012;367(17):1626–1635.
15. Lacy BE, Patel NK. Rome Criteria and a Diagnostic Approach to Irritable Bowel Syndrome. *J Clin Med*. 2017;6(11): pii: E99.
16. Roden DF, Altman KW. Causes of dysphagia among different age groups: a systematic review of the literature. *Otolaryngol Clin North Am*. 2013;46(6):965–987.
17. Schmulson MJ, Drossman DA. What is new in Rome IV. *J Neurogastroenterol Motil*. 2017;23(2):151–163.
18. Longstreth GF, Thompson WG, Chey WD, et al. Functional bowel disorders. *Gastroenterology*. 2006;130(5):1480–1491.
19. Cris,an IM, Dumitras,cu DL. Irritable bowel syndrome: peripheral mechanisms and therapeutic implications. *Clujul Med*. 2014;87(2):73–79.
20. Leffler DA, Lamont JT. Clostridium difficile infection. *N Engl J Med*. 2015;372(16):1539–1548.
21. Shah BJ, Rughwani N, Rose S. In the clinic. Constipation. *Ann Intern Med*. 2015;162(7):ITC-1.
22. Gallegos-Orozco JF, Foxx-Orenstein AE, Sterler SM, et al. Chronic constipation in the elderly. *Am J Gastroenterol*. 2012;107(1):18–25; quiz 26.
23. Novo C, Welsh F. Jaundice. *Surgery (Oxford)*. 2017;35(12):675–681.
24. Sarma AV, Wei JT. Clinical practice. Benign prostatic hyperplasia and lower urinary tract symptoms. *N Engl J Med*. 2012;367(3):248–257.
25. Hooton TM. Clinical practice. Uncomplicated urinary tract infection. *N Engl J Med*. 2012;366(11):1028–1037.

26. Gupta K, Trautner B. In the clinic: urinary tract infection. *Ann Intern Med*. 2012;156(5):ITC3-1.
27. Bettez M, Tu le M, Carlson K, et al. 2012 update: guidelines for adult urinary incontinence collaborative consensus document for the Canadian Urological Association. *Can Urol Assoc J*. 2012;6(5):354–363.
28. Markland AD, Vaughan CP, Johnson TM 2nd, et al. Incontinence. *Med Clin North Am*. 2011;95(3):539–554, x–xi.
29. Holroyd-Leduc JM, Tannenbaum C, Thorpe KE, et al. What type of urinary incontinence does this woman have? *JAMA*. 2008;299(12):1446–1456.
30. Felder S, Margel D, Murrell Z, et al. Usefulness of bowel sound auscultation: a prospective evaluation. *J Surg Educ*. 2014;71(5):768–773.
31. Cope Z. *The Early Diagnosis of the Acute Abdomen*. London: Oxford University Press; 1972.
32. McGee S. Chapter 49: Palpation and percussion of the abdomen. In: *Evidence-based Physical Diagnosis*. 3rd ed. Philadelphia, PA: Saunders; 2012:428–440.
33. de Bruyn G, Graviss EA. A systematic review of the diagnostic accuracy of physical examination for the detection of cirrhosis. *BMC Med Inform Decis Mak*. 2001;1:6.
34. Grover SA, Barkun AN, Sackett DL. Does this patient have splenomegaly? *JAMA*. 1993;270(18):2218–2221.
35. Kent KC. Clinical practice. Abdominal aortic aneurysms. *N Engl J Med*. 2014;371(22):2101–2108.
36. Lederle F. In the clinic. Abdominal aortic aneurysm. *Ann Intern Med*. 2009;150(9):ITC5-1.
37. Draft Update Summary: Abdominal Aortic Aneurysm: Primary Care Screening. U.S. Preventive Services Task Force. November 2017. Available at <https://www.uspreventiveservicestaskforce.org/Page/Document/UpdateSummaryDraft/abdominal-aortic-aneurysm-primary-care-screening>. Accessed July 9, 2018.
38. Cattau EL Jr; Benjamin SB, Knuff TE, Castell DO. The accuracy of the physical examination in the diagnosis of suspected ascites. *JAMA*. 1982;247(8):1164–1166.
39. McGee S. Chapter 50: Abdominal pain and tenderness. In: *Evidence-based Physical Diagnosis*. 3rd ed. Philadelphia, PA: Saunders; 2012:441–452.
40. Centers for Disease Prevention and Control. Viral Hepatitis Surveillance—United States, 2016. 2018. Available at <https://www.cdc.gov/hepatitis/statistics/2016surveillance/pdfs/2016HepSurveillanceRpt.pdf>. Accessed July 9, 2018.
41. Centers for Disease Prevention and Control. Hepatitis A. General Information. Available at <https://www.cdc.gov/hepatitis/hav/pdfs/hepageneralfactsheet.pdf>. Accessed June 13, 2018.
42. Advisory Committee on Immunization Practices (ACIP), Fiore AE, Wasley A, et al. Prevention of hepatitis A through active or passive immunization: recommendations of the Advisory Committee on Immunization Practices (ACIP). *MMWR Recomm Rep*. 2006;55(RR-7):1–23.
43. Schillie S, Harris A, Link-Gelles R, et al. Recommendations of the Advisory Committee on Immunization Practices for Use of a Hepatitis B Vaccine with a Novel Adjuvant. *MMWR Morb Mortal Wkly Rep*. 2018;67(15):455–458.
44. LeFevre ML. Screening for hepatitis B virus infection in nonpregnant adolescents and adults: U.S. Preventive Services Task Force recommendation statement. *Ann Intern Med*. 2014;161(1):58–66.

45. Weinbaum CM, Williams I, Mast EE, et al. Recommendations for identification and public health management of persons with chronic hepatitis B virus infection. *MMWR Recomm Rep*. 2008;57(RR-8):1–20.
46. U.S. Preventive Services Task Force, Owens DK, Davidson KW, et al. Screening for hepatitis B virus infection in pregnant women: U.S. Preventive Services Task Force reaffirmation recommendation statement. *JAMA*. 2019;322(4):349–354.
47. Moyer VA; U.S. Preventive Services Task Force. Screening for hepatitis C virus infection in adults: U.S. Preventive Services Task Force recommendation statement. *Ann Intern Med*. 2013;159(5):349–357.
48. Siegel RL, Miller KD, Jemal A. Cancer statistics, 2018. *CA Cancer J Clin*. 2018;68(1):7–30.
49. National Cancer Institute. Cancer Stat Facts: Colorectal Cancer. Available at <https://seer.cancer.gov/statfacts/html/colorect.html>. Accessed June 11, 2018.
50. Howlader N, Noone AM, Krapcho M, et al. SEER Cancer Statistics Review, 1975–2014. 2017. Available at https://seer.cancer.gov/csr/1975_2014/. Accessed June 11, 2018.
51. Edwards BK, Ward E, Kohler BA, et al. Annual report to the nation on the status of cancer, 1975–2006, featuring colorectal cancer trends and impact of interventions (risk factors, screening, and treatment) to reduce future rates. *Cancer*. 2010;116(3):544–573.
52. National Cancer Institute. Colorectal Cancer Prevention (PDQ®)-Health Professional Version. Available at <https://www.cancer.gov/types/colorectal/hp/colorectal-prevention-pdq>. Accessed June 11, 2018.
53. National Cancer Institute. Genetics of Colorectal Cancer (PDQ®)-Health Professional Version. Available at https://www.cancer.gov/types/colorectal/hp/colorectal-genetics-pdq#section/_1. Accessed June 11, 2018.
54. Holme O, Schoen RE, Senore C, et al. Effectiveness of flexible sigmoidoscopy screening in men and women and different age groups: pooled analysis of randomised trials. *BMJ*. 2017;356:i6673.
55. Holme O, Bretthauer M, Frerheim A, et al. Flexible sigmoidoscopy versus faecal occult blood testing for colorectal cancer screening in asymptomatic individuals. *Cochrane Database Syst Rev*. 2013; (9):CD009259.
56. Simon MS, Chlebowski RT, Wactawski-Wende J, et al. Estrogen plus progestin and colorectal cancer incidence and mortality. *J Clin Oncol*. 2012;30(32):3983–3990.
57. Chlebowski RT, Hendrix SL, Langer RD, et al. Influence of estrogen plus progestin on breast cancer and mammography in healthy postmenopausal women: The Women’s Health Initiative Randomized Trial. *JAMA*. 2003;289(24):3243–3253.
58. Manson JE, Hsia J, Johnson KC, et al. Estrogen plus progestin and the risk of coronary heart disease. *N Engl J Med*. 2003;349(6):523–534.
59. Cushman M, Kuller LH, Prentice R, et al. Estrogen plus progestin and risk of venous thrombosis. *JAMA*. 2004;292(13):1573–1580.
60. Lin JS, Piper MA, Perdue LA, et al. Screening for colorectal cancer: updated evidence report and systematic review for the US Preventive Services Task Force. *JAMA*. 2016;315(23):2576–2594.
61. U.S. Preventive Services Task Force, Bibbins-Domingo K, Grossman DC, et al. Screening for Colorectal Cancer: US Preventive Services Task Force Recommendation Statement. *JAMA*. 2016;315(23):2564–2575.

62. Wolf AMD, Fontham ETH, Church TR, et al. Colorectal cancer screening for average-risk adults: 2018 guideline update from the American Cancer Society. *CA Cancer J Clin*. 2018;68(4):250–281.
63. Rex DK, Boland CR, Dominitz JA, et al. Colorectal cancer screening: recommendations for physicians and patients from the U.S. Multi-Society Task Force on colorectal cancer. *Am J Gastroenterol*. 2017;112(7):1016–1030.
64. Centers for Disease Prevention and Control. Quick Facts. Colorectal Cancer Screening in U.S. Behavioral Risk Factor Surveillance System—2016. 2016. Available at <https://www.cdc.gov/cancer/colorectal/pdf/QuickFacts-BRFSS-2016-CRC-Screening-508.pdf>. Accessed June 11, 2018.
65. American College of Physicians. *Gastroenterology and Hepatology—Medical Knowledge Self-Assessment Program*. Philadelphia, PA: American College of Physicians; 2013.
66. Wilson J. In the clinic. Gastroesophageal reflux disease. *Ann Intern Med*. 2008;149:ITC2-1.
67. Talley NJ, Vakil NB, Moayyedi P, et al. American Gastroenterological Association technical review on the evaluation of dyspepsia. *Gastroenterology*. 2005;129(5):1756–1780.
68. Tack J, Talley NJ. Functional dyspepsia—symptoms, definitions and validity of the Rome III criteria. *Nat Rev Gastroenterol Hepatol*. 2013;10(3):134–141.
69. Fogel EL, Sherman S. ERCP for gallstone pancreatitis. *N Engl J Med*. 2014;370(2):150–157.
70. Ryan DP, Hong TS, Bardeesy N. Pancreatic adenocarcinoma. *N Engl J Med*. 2014;371(11):1039–1049.
71. Yadav D, Lowenfels AB. The epidemiology of pancreatitis and pancreatic cancer. *Gastroenterology*. 2013;144(6):1252–1261.
72. Katz LH, Guy DD, Lahat A, et al. Diverticulitis in the young is not more aggressive than in the elderly, but it tends to recur more often: systematic review and meta-analysis. *J Gastroenterol Hepatol*. 2013;28(8):1274–1281.
73. Acosta S. Mesenteric ischemia. *Curr Opin Crit Care*. 2015;21(2):171–178.
74. Sise MJ. Acute mesenteric ischemia. *Surg Clin North Am*. 2014;94(1):165–181.
75. DuPont HL. Acute infectious diarrhea in immunocompetent adults. *N Engl J Med*. 2014;370(16):1532–1540.
76. Cartwright SL, Knudson MP. Evaluation of acute abdominal pain in adults. *Am Fam Physician*. 2008;77(7):971–978.

CHAPTER 20

Male Genitalia

The Bates' suite offers these additional resources to enhance learning and facilitate understanding of this chapter:

- *Bates' Pocket Guide to Physical Examination and History Taking*, 9th edition
- *Bates' Visual Guide to Physical Examination* (Vol. 14: Male Genitalia, Rectum, Anus, and Prostate)
- thePoint online resources, for students and instructors:
<http://thepoint.lww.com>

ANATOMY AND PHYSIOLOGY

Genitalia

Review the anatomy of the male genitalia ([Fig. 20-1](#)). The *shaft of the penis* is formed by three columns of vascular erectile tissue: the *corpus spongiosum*, containing the *urethra*, and two *corpora cavernosa*. The corpus spongiosum extends from the bulb of the penis to the cone-shaped *glans* with its expanded base, or *corona*. In an uncircumcised penis, the glans is covered by a loose, hood-like fold of skin called the *prepuce* or *foreskin*, where **smegma**, or secretions of the glans, may collect. The urethra is located in the ventral midline of the shaft of the penis; urethral abnormalities may sometimes be felt there. The urethra opens into the vertical slit-like urethral *meatus* located somewhat ventrally at the tip of the glans.

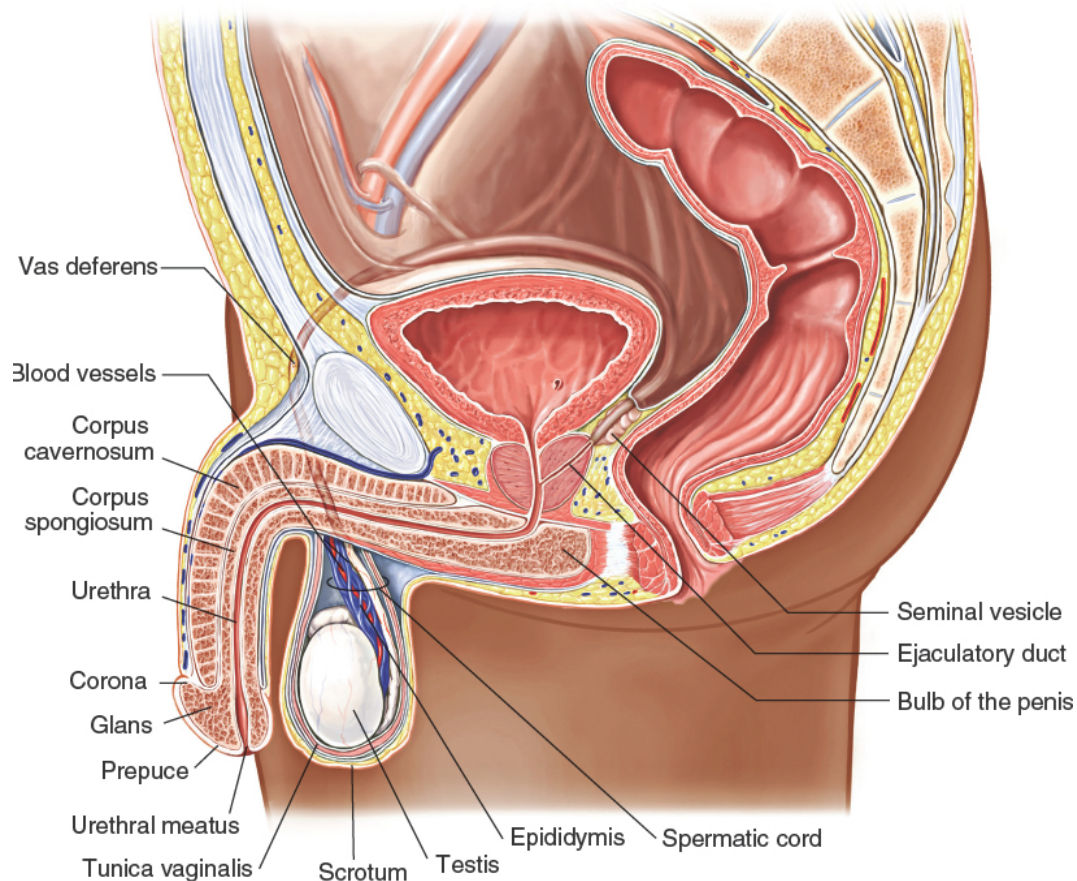

FIGURE 20-1. Anatomy of male genitalia, sagittal view.

The *testes* are paired ovoid glands consisting primarily of seminiferous tubules and interstitial tissue, covered by a fibrous outer coating, the *tunica albuginea*. The testes are normally 1.5 to 2 cm in length for prepubertal boys and 4 to 5 cm post puberty. Surrounding or appended to the testes are several structures. The *scrotum* is a loose, wrinkled pouch of skin and underlying *tunica dartos* (*Dartos muscle*). The scrotum is divided into two compartments, each containing a *testis* or *testicle*. Covering the testis, except posteriorly, is the serous membrane of the *tunica vaginalis*, derived from the peritoneum of the abdomen and brought down into the scrotum during testicular descent through the deep internal inguinal ring. The *parietal layer* of the tunica vaginalis cloaks the anterior two-thirds of the testis, and the *visceral layer* lines the adjacent scrotum. On the posterolateral surface of each testis is the softer, comma-shaped *epididymis*, consisting of tightly coiled tubules emanating from the testis that become the *vas deferens*. The

epididymis is normally separated from the testis by a palpable *sulcus* and provides a reservoir for storage, maturation, and transport of sperm.

If the peritoneal lining remains an open channel to the scrotum, it can give rise to an *indirect inguinal hernia*.

The parietal and visceral layers form a potential space for the abnormal fluid accumulation of a *hydrocele*.

During ejaculation, the *vas deferens*, a firm muscular cord-like structure, transports sperm from the tail of the epididymis along a somewhat circular route to the urethra. The vas ascends from the scrotal sac into the pelvic cavity through the *inguinal canal*, then loops anteriorly over the ureter to the prostate behind the bladder. There, it merges with the *seminal vesicle* to form the *ejaculatory duct*, which traverses the prostate and empties into the urethra. Secretions from the vasa deferentia, the seminal vesicles, and the prostate all contribute to the *seminal fluid*. Within the scrotum, each vas is closely associated with blood vessels, nerves, and muscle fibers. These structures make up the *spermatic cord*.

Groin

The *groin* or the *inguinal area* lies in the junctional area between the lower part of the abdomen and the thigh on either side of the pubic bone. The basic landmarks in the groin are the *anterior superior iliac spine* in the iliac bone, the *pubic tubercle* of the superior ramus of the pubic bone, and the *inguinal ligament* that runs between them, which are readily identified (Fig. 20-2).

The *inguinal canal*, which lies medial to and roughly parallel to the *inguinal ligament*, forms a tunnel for the vas deferens as it passes through the abdominal muscles. The internal opening of the canal, the *internal inguinal ring*, is approximately 1 cm above the midpoint of the inguinal ligament. Neither the canal nor the internal ring is palpable through the abdominal wall. The exterior opening of the tunnel, the *external inguinal ring*, is a triangular slit-like structure palpable just above and lateral to the pubic tubercle.

The *femoral canal* lies below the inguinal ligament. Although this canal is not visible, you can estimate its location by placing your right index finger,

from below, on the right femoral artery. Your middle finger will then overlie the femoral vein; your third finger, the femoral canal.

Femoral hernias protrude at this location and are more likely to present as emergencies with bowel incarceration or strangulation.

The *femoral artery* enters the thigh from behind the inguinal ligament as the common femoral artery. The *femoral vein*, which drains blood from the lower extremity, ends at the inferior margin of the inguinal ligament where it becomes the external iliac vein. The femoral vein accompanies and lies medial to the femoral artery in the *femoral sheath* right behind the inguinal ligament.

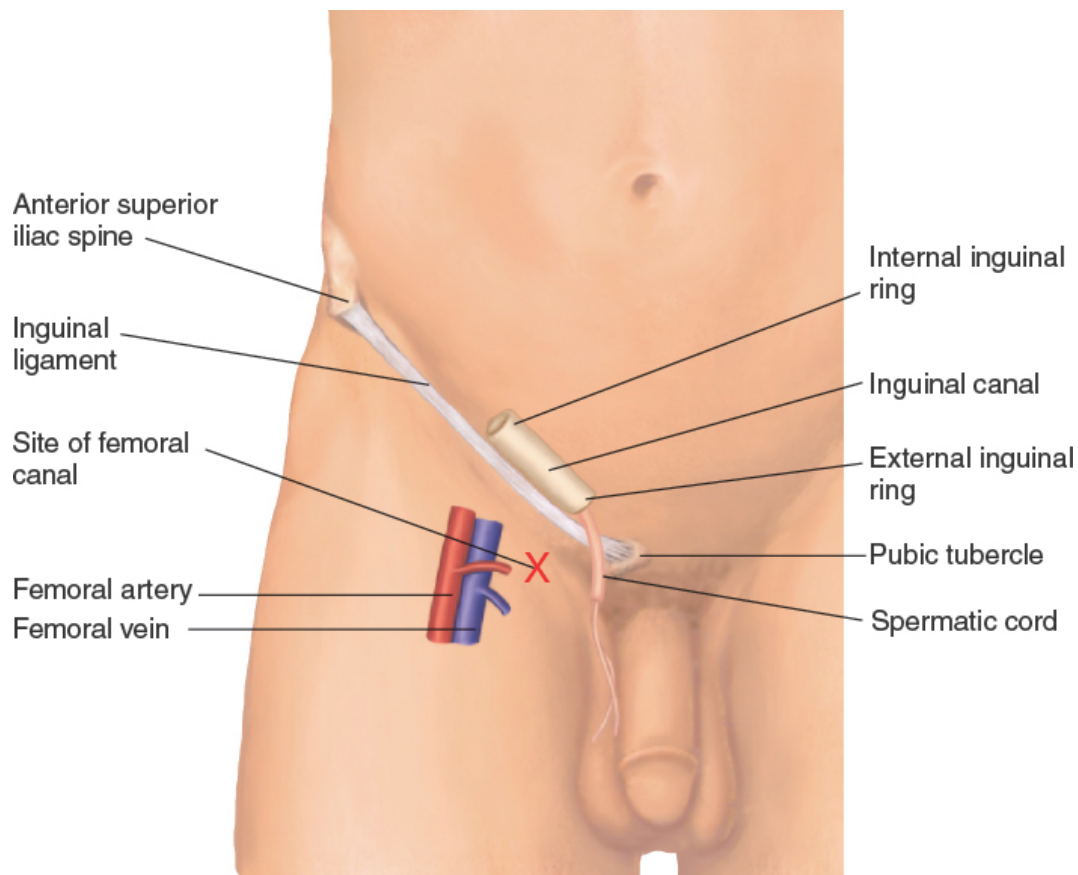

FIGURE 20-2. Anatomic landmarks of the right groin.

When loops of bowel force their way through the inguinal canal, they produce *inguinal hernias*, **Indirect inguinal hernias**

develop at the internal inguinal ring, where the spermatic cord exits the abdomen. **Direct inguinal hernias** arise more medially due to weakness in the floor of the inguinal canal and are associated with straining and heavy lifting. See [Table 20-5, Course, Presentation, and Differentiation of Hernias in the Groin](#), p. 695.

Lymphatics

Lymph drainage from the penis passes primarily to the deep inguinal and external inguinal nodes. Lymph vessels from the scrotum drain into the superficial inguinal lymph nodes. Lymphatic drainage from the testes parallels their venous drainage: The left testicular vein empties into the left renal vein, and the right testicular vein empties into the inferior vena cava. The connecting lumbar and pre-aortic lymph nodes in the abdomen are clinically undetectable.

When you find an inflammatory or suspect a possible malignant lesion on the penis, scrotum, or testes, assess the inguinal nodes carefully for enlargement or tenderness. See [Chapter 17, Peripheral Vascular System](#), p. 566 for further discussion of the inguinal nodes.

Male Sexual Development and Function

Gonadotropin-releasing hormone (GRH) from the hypothalamus stimulates pituitary secretion of *luteinizing hormone (LH)* and *follicle-stimulating hormone (FSH)*. LH acts on the interstitial Leydig cells to promote synthesis of *testosterone*, which is converted in target tissues to *5 α -dihydrotestosterone (5 α -DHT)*. It is 5 α -DHT that triggers pubertal growth of the male genitalia; prostate; seminal vesicles; and secondary sex characteristics, such as facial and body hair, musculoskeletal growth, and enlargement of the larynx with its associated low-pitched voice. FSH regulates sperm production by the germ cells and Sertoli cells of the *seminiferous tubules*.

Male sexual function depends on normal levels of testosterone, arterial blood flow from the internal iliac artery to the internal pudendal artery and its

penile artery and branches, and intact neural innervation from α -adrenergic and cholinergic pathways. Erection from venous engorgement of the corpora cavernosa results from two types of stimuli. Visual, auditory, and erotic cues trigger sympathetic outflow from higher brain centers to the T11 through L2 levels of the spinal cord. Tactile stimulation initiates sensory impulses from the genitalia to the S2 to S4 reflex arcs and the parasympathetic pathways through the pudendal nerve. Both sets of stimuli appear to increase levels of nitric oxide and cyclic guanosine monophosphate, resulting in local vasodilation.

HEALTH HISTORY: GENERAL APPROACH

Taking a patient's sexual and genital health history can be an uncomfortable topic to address. Clinicians and educators recognize the importance of a robust education in sexual health, yet training and clinical expertise remain limited.^{1–5} It is important for a clinician to ensure that patients feel comfortable so that they are open and honest regarding their history and symptoms. This is accomplished by addressing questions in a respectful, direct, nonjudgmental, and sensitive way. Your skill and comfort will grow with repetition and practice, so do not be discouraged if it is difficult at first. Patience with yourself and your patients is key in developing your own style for breaching the topics of sexual health. It is an important aspect of the patient interview, regardless of age, sexual orientation, gender identity, comorbidities, socioeconomic factors, or disabilities.

Common or Concerning Symptoms

- Penile discharge or lesions and scrotal or testicular pain, swelling, or lesions
- Sexually transmitted infections (see [Chapter 6](#), Health Maintenance and Screening, pp. 180–183)

Penile Discharge or Lesions and Scrotal or Testicular Pain, Swelling, or Lesions

Ask about any discharge from the penis, dripping, or staining of underwear. If penile discharge is present, clarify the amount; color; and any fever, chills, rash, or associated symptoms.

Look for yellow penile discharge in gonorrhea; white discharge in nongonococcal urethritis from *Chlamydia*. See Table 20-1, Sexually Transmitted Infections of the Male Genitalia, p. 691.

Rash, tenosynovitis, monoarticular arthritis, even meningitis, not always with urogenital symptoms, occur in disseminated gonorrhea.

Inquire about sores or growths on the penis.

Look for an ulcer in syphilitic chancre and herpes, multiple frond-like genital warts from human papillomavirus (HPV).

Ask about pruritus or intense itching. Look for excoriations made from scratching.

Suspect scabies or pediculosis pubis (lice) in a patient complaining of intense pruritus with evidence of penile or pubic excoriations.

Ask about swelling or pain in the scrotum or on the testicles.

Look for scrotal swelling in mumps orchitis, scrotal edema, and testicular cancer, and pain in testicular torsion, epididymitis, and orchitis.

See Table 20-2, Abnormalities of the Penis and Scrotum, p. 692, and Table 20-3, Abnormalities of the Testis, p. 693.

Sexually Transmitted Infections

Review any previous genital symptoms or past history of infection from herpes, gonorrhea, or syphilis.

Men who engage in high-risk sexual behaviors (multiple sex partners, condomless sex), use illicit drugs, or have a prior history of sexually transmitted infections (STIs) are at increased

risk of human immunodeficiency virus (HIV) infection and other STIs.

Because STIs may involve other areas of the body, explain to the patient that, “sexually transmitted infections can involve any body opening where you have sex. That’s why it is important for me to know the kinds of sex you have had—anal, vaginal, or oral—in the past 3 months.”

Infections from oral–penile transmission include gonorrhea, chlamydia, syphilis, and herpes. Symptomatic or asymptomatic proctitis may follow anal intercourse.

Ask about symptoms such as sore throat, diarrhea, rectal bleeding, and anal itching or pain.

Because many infected individuals do not have symptoms or risk factors, ask all patients, “Do you have any concerns about HIV infection?” and discuss the need for *universal testing for HIV*.^{6–10}

Review questions about sexual health in the Sexual History section of Chapter 3, Health History, pp. 94–97.

Look for evidence of other systemic illnesses as well as other symptoms such as fever, dysuria, skin rashes, joint pains (arthralgias or arthritis), and conjunctivitis.

Fever and dysuria in a man suggests acute prostatitis, acute pyelonephritis, disseminated gonococcal infection, syphilis, or postobstructive urinary tract infection. Characteristic skin rashes can be seen in reactive arthritis, gonococcemia, and secondary syphilis. Joint pains can be seen in systemic disseminated gonococcal infection. Conjunctivitis suggests reactive arthritis.

PHYSICAL EXAMINATION: GENERAL APPROACH

Many students at the start of their training may feel uneasy about examining the male genitalia. “How will the patient react?” “Will he let me examine him?” “What if he develops an erection during the examination?” Explain to the patient what is involved and review each step of the examination so that he feels reassured and knows what to expect. When needed, request an assistant to accompany you. Occasionally, if the patient has an erection, explain that this is a normal response, finish your examination, and proceed with a calm demeanor. If the patient refuses the examination, try to explore his reasoning for refusal.

During the genital examination, the patient may either be standing or sitting but ensure that you expose only the areas you are examining at any given time to promote his comfort. For example, when the patient is supine, the gown should cover his chest and abdomen. Place a drape at the midthigh. Expose the genitalia and inguinal areas and make sure that you wear gloves at all times. When treating younger patients, it is important to review their sexual maturity rating so that you can more accurately document your findings on examination.

See the Tanner stages of sexual maturity in [Chapter 25, Children: Infancy through Adolescence](#), p. 1048.

TECHNIQUES OF EXAMINATION

Key Components of the Male Genitalia Examination

- Inspect the skin, prepuce, and glans (ulcers, scars, nodules, inflammation).
- Inspect the urethral meatus (discharge), and, if indicated, strip or “milk” the penile shaft.
- Palpate the shaft of the penis (induration, tenderness).
- Inspect the scrotum including skin, hair, and contour (lesion, swelling, veins, bulging masses, asymmetry).
- Palpate each testis including the epididymis and spermatic cord (presence, size, shape, consistency, symmetry, tenderness,

masses, nodules).

- Perform special techniques as indicated:
 - Evaluate for groin hernias:
 - Inspect for a groin bulge.
 - Palpate for an inguinal hernia (direct or indirect).
 - Palpate for a femoral hernia.
- Evaluate for scrotal mass.

Penis

Inspection.

Inspect the penis, including:

See [Table 20-2, Abnormalities of the Penis and Scrotum](#), p. 692.

- *Skin*. Inspect the skin on the ventral and dorsal surfaces and the base of the penis for excoriations or inflammation, lifting the penis when necessary.

Pubic or genital excoriations suggest *pediculosis pubis* (lice or crabs) or sometimes scabies in the pubic hair.

- *Prepuce* (foreskin). If present, retract the prepuce or ask the patient to retract it. This step is essential for the detection of chancres and carcinomas. *Smegma*, a cheesy, whitish material, may accumulate normally under the foreskin.

Phimosis is a tight prepuce that cannot be retracted over the glans. **Paraphimosis** is a tight prepuce that, once retracted, cannot be returned. Edema ensues.

- *Glans*. Look for any ulcers, scars, nodules, or signs of inflammation.

Balanitis is inflammation of the glans; *balanoposthitis* is inflammation of the glans and prepuce.

- *Urethral meatus*. Inspect the location of the urethral meatus.

Hypospadias is a congenital ventral displacement of the meatus on the penis, while *epispadias* is a congenital dorsal

displacement (see p. 692).

Compress the glans gently between your index finger above and your thumb below (Fig. 20-3). This maneuver should open the urethral meatus and allow you to inspect it for spontaneous discharge. Normally, there is none.

If the patient has reported a urethral discharge that you are unable to see, ask him to strip or “milk” the shaft of the penis from its base to the glans. Alternatively, do this yourself. This maneuver may expel some discharge from the urethral meatus for appropriate examination. Have a culture swab or glass slide and culture materials ready.



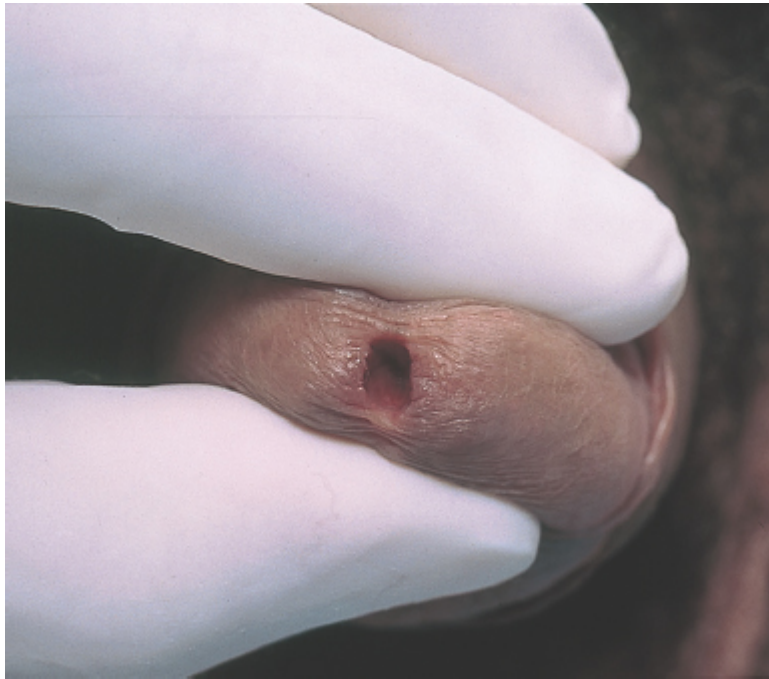

FIGURE 20-3. Gently compressing the glans to inspect the urethral meatus.

Purulent, cloudy or yellow discharge sometimes signals gonococcal urethritis; scanty white or clear discharge can signal nongonococcal urethritis. The quality of the discharge is a useful clue but is insufficient to diagnose a specific type of urethritis. A definitive diagnosis requires Gram stain and culture.

Palpation.

Palpate the shaft of the penis between your thumb and first two fingers, noting any induration. Palpate any abnormality of the penis, noting any induration or tenderness.

On the dorsal side of the penis, plaques of Peyronie disease can sometimes be palpated under the skin on the right or left aspect of the shaft in the corpora cavernosa.

Urethral strictures most commonly occur in the proximal urethra, but induration or firmness along the ventral surface of the penis suggests a urethral stricture or possibly a carcinoma.

If you retract the foreskin, replace it before proceeding on to examine the scrotum.

Scrotum and Scrotal Contents

Inspection.

Inspect the scrotum, including:

See [Table 20-2, Abnormalities of the Penis and Scrotum](#), p. 692.

- *Skin.* Lift up the scrotum so that you can inspect its posterior surface. Note any lesions or scars. Inspect the pubic hair distribution.

Inspection may reveal scrotal nevi, hemangiomas, or telangiectasias as well as STIs including condyloma or ulcers from herpes and chancroid (painful) and syphilis and lymphogranuloma venereum (painless), with associated inguinal lymphadenopathy.¹¹

- *Scrotal contours.* Inspect for swelling, lumps, veins, bulging masses, or asymmetry of the left and right hemiscrotum.

A poorly developed scrotum on one or both sides suggests **cryptorchidism** (an undescended testicle). Common scrotal swellings include indirect inguinal hernias, hydroceles, scrotal edema, and, rarely, testicular carcinoma.

- *Inguinal areas.* Note any erythema, excoriation, or visible adenopathy.



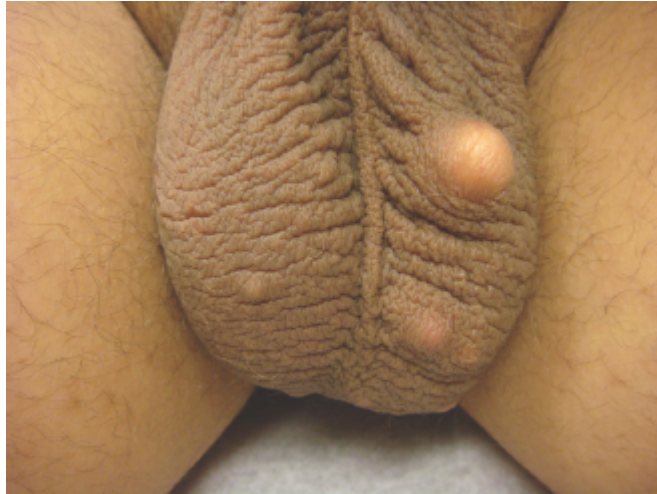

FIGURE 20-4. Benign scrotal epidermoid cysts. (From Goodheart H, Gonzalez M. *Goodheart's Photoguide to Common Pediatric and Adult Skin Disorders*. 4th ed. Wolters Kluwer; 2016, Fig. 30-28.)

Erythema and mild excoriation point to fungal infection, not uncommon in this moist area.

There may be dome-shaped white or yellow papules or nodules formed by occluded follicles filled with keratin debris of desquamated follicular epithelium. Such epidermoid cysts are common, frequently multiple, and benign (Fig. 20-4).

Palpation.

If using a one-handed technique, *palpate each testis and epididymis* between your thumb and first two fingers (Fig. 20-5). If using two hands, cradle the testis at both poles in the thumb and fingertips of both hands. Palpate the scrotal contents as you gently slide them back and forth from the fingertips of one hand to the other, without changing the position of your hands as they cup the scrotum. This technique is comfortable for the patient and allows a subtle controlled and accurate examination. The testes should be firm but not hard, descended, symmetric, or nontender, and they should also be without masses.¹¹



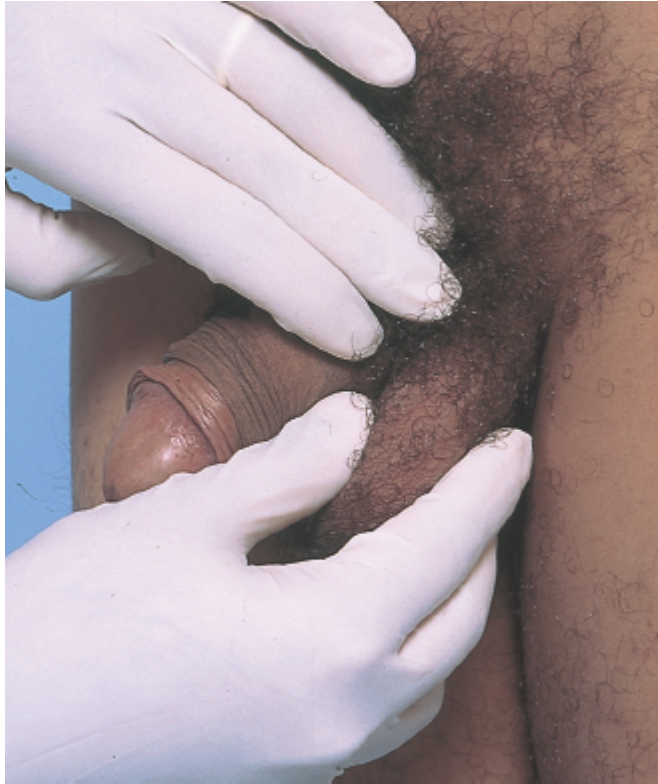

FIGURE 20-5. Palpating the testis and epididymis using one-handed technique.

See [Table 20-3](#), Abnormalities of the Testis, p. 693, and [Table 20-4](#), Abnormalities of the Epididymis and Spermatic Cord, p. 694.

Tender painful scrotal swelling is present in acute epididymitis, acute orchitis, **testicular torsion**, and strangulated inguinal hernias.

- For each testis, assess size, shape, consistency, and tenderness; feel for any nodules. Pressure on the testis normally produces a deep visceral pain.

Any painless nodule on the testis raises the possibility of testicular cancer, a potentially curable cancer with a peak incidence between the ages 15 and 34 years. Recall that lymph drainage from the testes parallels retroperitoneal venous flow from the renal vein and inferior vena cava, the primary site of lymph node involvement in testicular cancer (see p. 688).

- Palpate the epididymis on the posterior surface of each testicle without applying excess pressure, which can cause discomfort. Normally, it should not be tender. The epididymis feels nodular and cord-like and should not be confused with an abnormal lump.
- Palpate each spermatic cord, including the vas deferens, between your thumb and fingers, from the epididymis to the external inguinal ring (Fig. 20-6). The vas deferens feels slightly stiff and tubular and is distinct from the accompanying vessels of the spermatic cord.



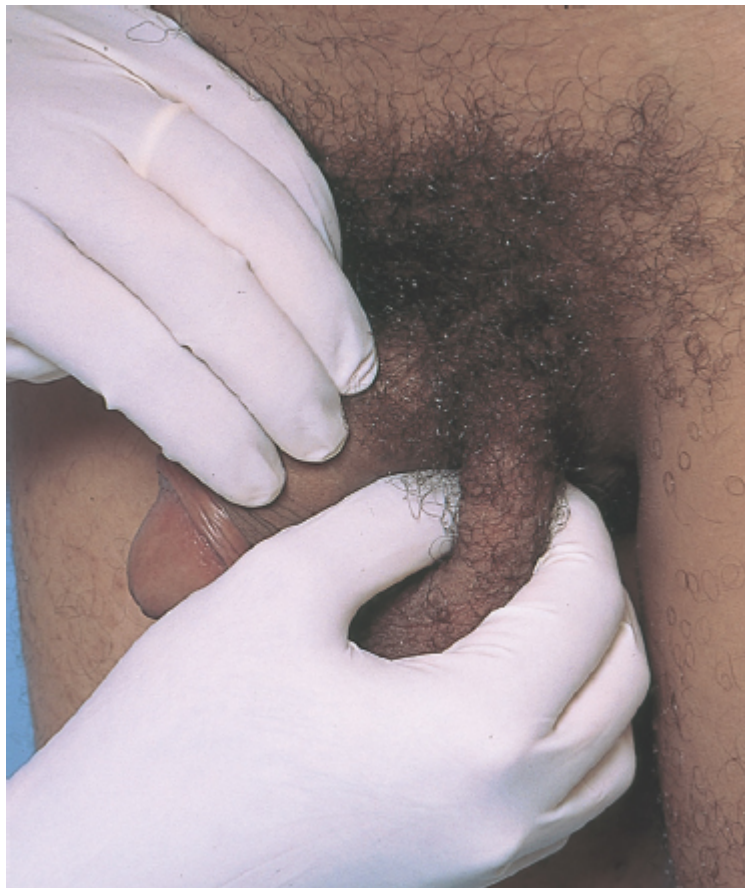

FIGURE 20-6. Palpating the spermatic cord.

The vas deferens, if chronically infected, may feel thickened or beaded. A cystic structure in the spermatic cord suggests a hydrocele of the cord.

SPECIAL TECHNIQUES

Evaluating Groin Hernias

The lifetime risk of developing a *groin hernia* (*inguinal* or *femoral hernia*) is approximately 25% in men but <5% in women. Approximately 96% of groin hernias are inguinal and 4% are femoral. However, femoral hernias, which occur more often in older women (median age of presentation is 60 to 79 years), lead to a higher proportion of emergency operations due to the higher risk of the hernia contents being trapped within the hernia sac (*incarceration*) and causing ischemia and necrosis (*strangulation*).¹²

Examination for groin hernias is best done with the patient standing but can also be performed with the patient in the supine position. The techniques for examination and examiner hand placement are the same for both positions. The techniques that follow apply to the standing position but can be replicated for the supine position depending on examiner preference.

Inspection.

Sitting comfortably in front of the patient, with the patient standing and an assistant present, if indicated, inspect the inguinal regions and genitalia for bulging areas and asymmetry.

A bulge suggests a groin hernia. Groin hernias in women often do not have a visible bulge.¹²

Femoral hernias most commonly present inferior to the inguinal ligament and medial to the femoral artery.¹²

Palpation.

Palpate for an inguinal hernia, using the techniques below. Continue to face the patient, who should still be standing.

See Table 20-5, Course, Presentation, and Differentiation of Hernias in the Groin, p. 695.

- To examine for an inguinal hernia on either side (Fig. 20-7), place the tip of your dominant index finger at the anterior inferior margin of the scrotum, staying superficial to the testes, then move your finger and hand

upward toward the external inguinal ring, invaginating the redundant scrotal skin beneath the peripubic fat pad next to the base of the penis.

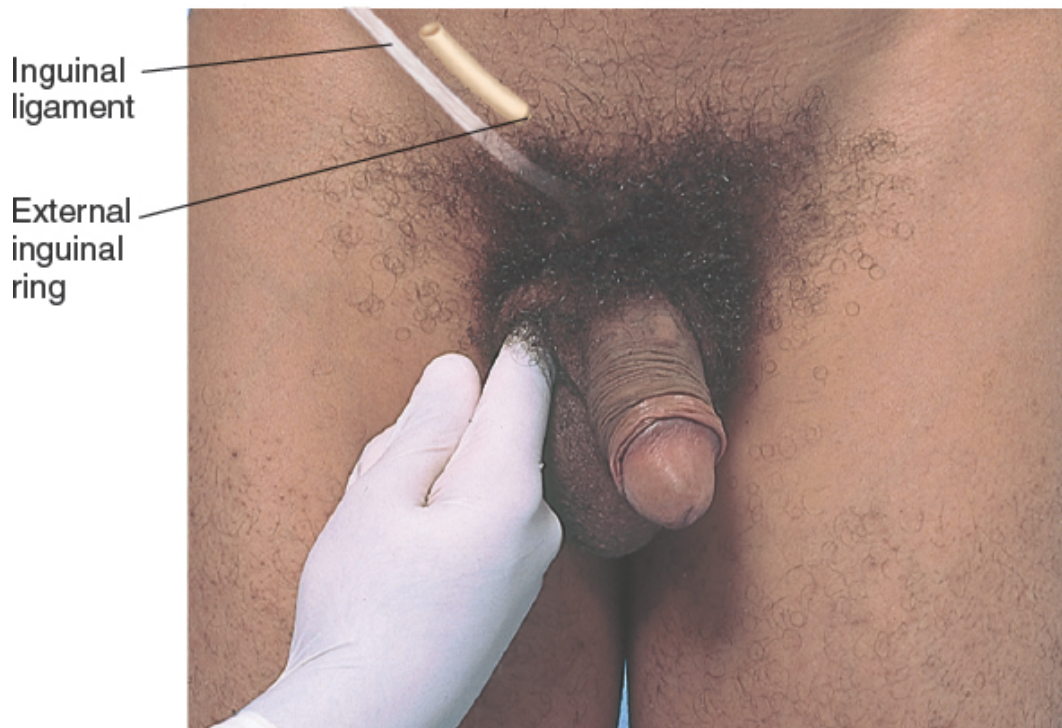

FIGURE 20-7. Invaginating redundant scrotal skin toward external inguinal ring to detect a right inguinal hernia.

- Follow the spermatic cord upward to the inguinal ligament. Find the triangular slit-like opening of the external inguinal ring just above and lateral to the pubic tubercle. Palpate the external inguinal ring and its floor. Ask the patient to cough. Palpate for a distinct bulge or mass that moves against your stationary finger during the cough.

A bulge near the external inguinal ring suggests a **direct inguinal hernia**. A bulge near the internal inguinal ring suggests an **indirect inguinal hernia**.

Experts note that distinguishing the type of hernia is difficult, with sensitivity and specificity of 74% and 96%, respectively. Ultrasonography of the groin may be particularly useful in clinically doubtful cases.¹³

See Table 20-5, Course, Presentation, and Differentiation of Hernias in the Groin, p. 695.

- The external ring may be large enough for you to gently palpate obliquely along the inguinal canal toward the internal inguinal ring. Again, ask the patient to cough. Check for a bulge that slides down the inguinal canal and taps against the fingertip.

Hernias warrant surgical evaluation, especially when symptomatic or incarcerated.^{14,15} Chance of incarceration is low, estimated at 0.3% to 3% per year, and is 10 times more common with indirect hernias.^{13,16}

- Use the same techniques with the same dominant finger to examine both sides.

If your findings suggest an inguinal hernia, but it does not spontaneously return to the abdomen upon lying down, gently try to reduce it by sustained pressure with your fingers. Do not attempt this maneuver if the mass is tender or the patient reports nausea and vomiting.

A hernia is *incarcerated* when its contents cannot be returned to the abdominal cavity. A hernia is *strangulated* when the blood supply to the entrapped contents is compromised. Suspect strangulation in the presence of tenderness, nausea, and vomiting, and consider surgical intervention.¹⁷

See Table 20-5, Course, Presentation, and Differentiation of Hernias in the Groin, p. 695.

- Can you get your fingers above the mass in the scrotum?

If you can place your fingers above the mass, it is probably not a hernia, and you should suspect the presence of a **hydrocele**.

- With the patient standing, palpate the spermatic cord about 2 cm above the testis. Have the patient hold his breath and “bear down” against a closed glottis for about 4 seconds (Valsalva maneuver).

During this maneuver, a temporary increase in the diameter of the spermatic cord indicates filling of abnormally dilated

spermatic veins draining the testis, suggesting a **varicocele**.

- Swelling in the scrotum can also be evaluated by *transillumination*. After darkening the room, hold a strong light source behind the scrotum, which will demonstrate whether the mass is cystic (light shines through as a red glow) or solid (light blocked by the mass).

Transillumination of the scrotal mass may help distinguish a *hydrocele* from an intestine-containing hernia. Those containing blood or tissue, such as a normal testis, a tumor, or most hernias, do not transilluminate.

Palpate for a femoral hernia by placing your fingers on the anterior thigh in the region medial to the femoral canal. Start by locating the femoral pulse in the upper portion of the thigh and moving medially toward the pubic tubercle. Ask the patient to strain down again or cough. Note any swelling or tenderness.

Evaluating a Possible Scrotal Mass. To assess a possible groin hernia presenting as a mass in the scrotum, ask the patient to lie down. If the mass disappears by returning to the abdomen by itself (*reducible*), it likely to be an indirect inguinal hernia. The patient can often tell you what happens to his swelling when lying down and may be able to demonstrate how he reduces it himself.

Testicular Self-Examination

Testicular cancer is not common. About 1 of every 250 males will develop testicular cancer at some point during their lifetime.¹⁸ The U.S. Preventive Services Task Force (USPSTF) advised against screening for testicular cancer in asymptomatic adolescent or adult males (grade D).¹⁹ Although the American Cancer Society (ACS) does not recommend routine testicular self-examination (TSE) for screening, it advises men to be aware of testicular cancer and to see a clinician right away if they find a lump in a testicle. The clinician may wish, however, to teach the TSE to enhance a patient's health awareness and self-care, especially for high-risk patients. [Box 20-1](#) provides instructions for TSE.²⁰

For high-risk patients, review the risk factors for testicular carcinoma: cryptorchidism, which confers a high risk for testicular carcinoma in the undescended testicle; history of carcinoma in the contralateral testicle; mumps orchitis; inguinal hernia; hydrocele in childhood; and positive family history.

Box 20-1. Patient Instructions for Testicular Self-Examination

This examination is best performed after a warm bath or shower.^{20,21} This way, the scrotal skin is warm and relaxed. It is best to do the test while standing.

- Standing in front of a mirror, check for any swelling on the skin of the scrotum.
- With the penis out of the way, gently feel your scrotal sac to locate a testicle. Examine each testicle separately.
- Use one hand to stabilize the testicle. Using the fingers and thumb of your other hand, firmly but gently feel or roll the testicle
- between your fingers. Feel the entire surface. Find the epididymis. This is a soft, tube-like structure at the back of the testicle that collects and carries sperm and is not an abnormal lump. Check the other testicle and epididymis the same way.
- If you find a hard lump, an absent or enlarged testicle, a painful swollen scrotum, or any other differences that do not seem normal, do not wait. See your health care provider right away.



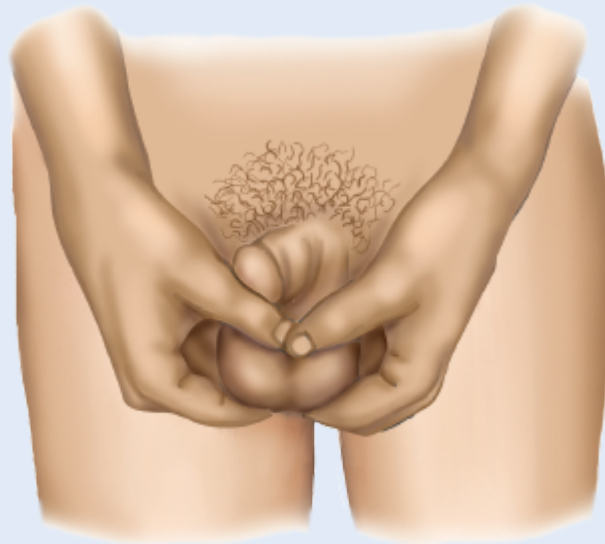

As noted by the American Cancer Society, “It’s normal for one testicle to be slightly larger than the other, and for one to hang lower than the other. You should also know that each normal testicle has a small, coiled tube (epididymis) that can feel like a small bump on the upper or middle outer side of the testicle. Normal testicles also have blood vessels, supporting tissues, and tubes that carry sperm. Some men may confuse these with abnormal lumps at first. If you have any concerns, ask your doctor or clinician.”

RECORDING YOUR FINDINGS

Note that initially you may use sentences to describe your findings; later you will use phrases. The style below contains phrases appropriate for most write-ups.

Recording the Male Genitalia Examination

“Circumcised penis. No penile discharge or lesions. No scrotal swelling or discoloration. Testes descended bilaterally, smooth, without masses. Epididymis is nontender. No inguinal or femoral hernias.”

OR

“Uncircumcised penis; prepuce easily retractable. No penile discharge or lesions. No scrotal swelling or discoloration. Testes descended bilaterally; right testicle smooth; 1 × 1 cm firm nodule on left lateral testicle. It is fixed and nontender. Epididymis nontender. No inguinal or femoral hernias.”

These findings are suspicious for *testicular carcinoma*.

HEALTH PROMOTION AND COUNSELING: EVIDENCE AND RECOMMENDATIONS

Important Topics for Health Promotion and Counseling

- Testicular cancer

Testicular Cancer

An estimated 9,310 American males were diagnosed with testicular cancer in 2018, though only about 400 testicular cancer deaths were expected.^{16,21} While testicular cancer is rare, it is the most commonly diagnosed cancer in white men from age 20 years to age 34 years; the risk of diagnosis in white men is five times higher than for black men and three times higher than for Asian American and American Indian men. Hispanic/Latino men have a risk in between that of white and Asian-American men.¹⁹ A major risk factor for testicular cancer is cryptorchidism (undescended testicle), which confers a 3- to 17-fold increased cancer risk.²² Other risk factors include family history, Klinefelter syndrome, and HIV infection. About 70% of testicular cancers are localized at diagnosis; most are curable even when found at advanced stage. In 2011, the USPSTF concluded that meaningful health benefits from screening are unlikely, either by clinical examination or self-examination, and advised against screening for testicular cancer in asymptomatic adolescent or adult males (grade D).¹⁸ In contrast, the ACS supports testicular examination as part of a general physical examination.²³ The ACS does not have a recommendation for regular TSE, but does advise men to seek medical attention for any of the following: a painless lump, swelling, or enlargement in either testicle; pain or discomfort in a testicle or the scrotum; breast growth or soreness; or a feeling of heaviness or a dull ache in the lower abdomen or the groin.²¹

For screening for STIs, HPV, and HIV and counseling about sexual practices, see Chapter 6, Health Maintenance and Screening, pp. 180–183.

Table 20-1. Sexually Transmitted Infections of the Male Genitalia



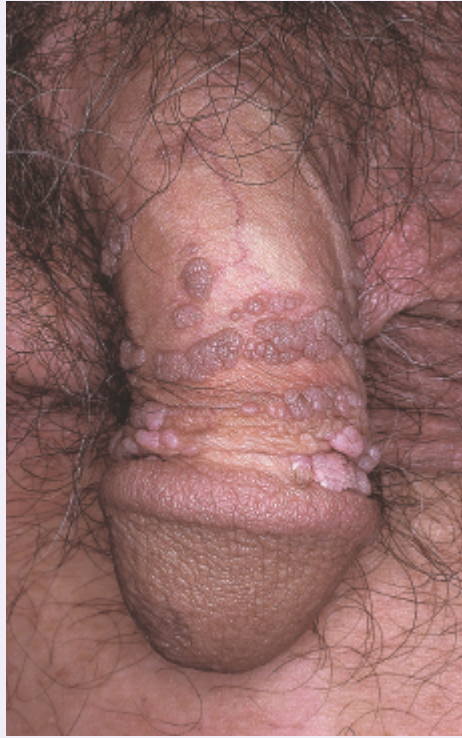

Genital Warts (Condylomata Acuminata)

- *Appearance*: Single or multiple papules or plaques of variable shapes; may be round, acuminate (pointed), or thin and slender. May be raised, flat, or cauliflower-like (verrucous).
- *Causative organism*: HPV, usually subtypes 6, 11; carcinogenic subtypes rare, approximately 5%–10% of all anogenital warts. *Incubation*: weeks to months; infected contact may have no visible warts.
- Can arise on penis, scrotum, groin, thighs, anus; usually asymptomatic, occasionally cause itching and pain.
- May disappear without treatment.



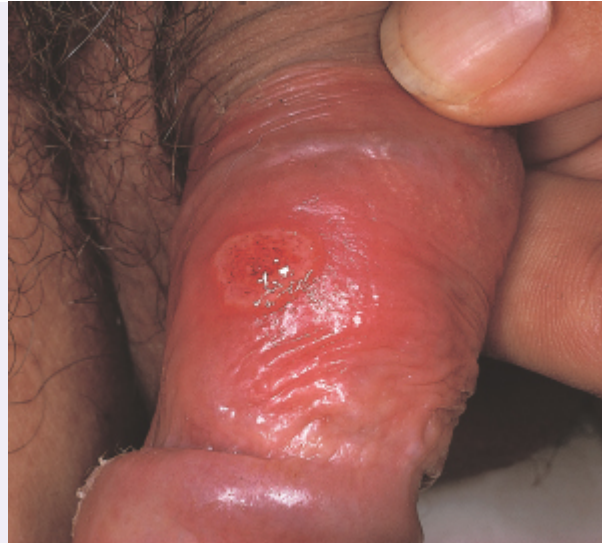

Primary Syphilis

- **Appearance:** Small red papule that becomes a chancre, a painless erosion up to 2 cm in diameter. Base of chancre is clean, red, smooth, and glistening; borders are raised and indurated. Chancre heals within 3–8 wks.
- **Causative organism:** *Treponema pallidum*, a spirochete. **Incubation:** 9–90 days after exposure.
- May develop inguinal lymphadenopathy within 7 days; lymph nodes are rubbery, nontender, mobile.
- 20–30% of patients develop secondary syphilis while chancre still present (suggests coinfection with HIV).
- Distinguish from: genital herpes simplex; chancroid; granuloma inguinale from *Klebsiella granulomatis* (rare in the United States; four variants, so difficult to identify).



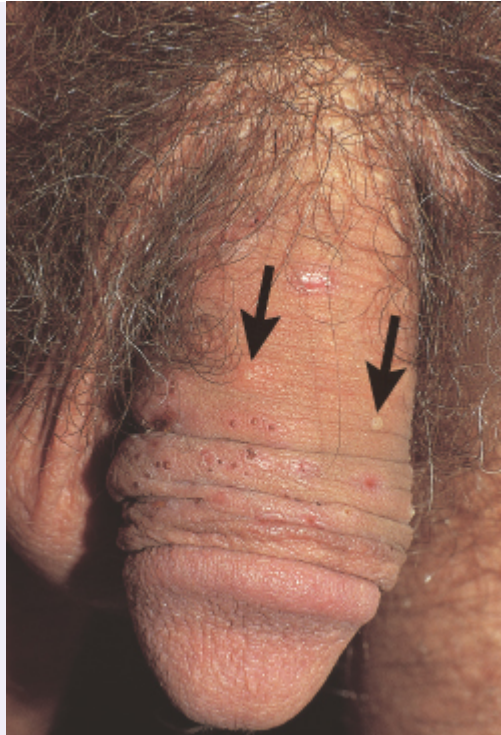

Genital Herpes Simplex

- Appearance: Small scattered or grouped vesicles, 1–3 mm in size, on glans or shaft of penis. Appear as erosions if vesicular membrane breaks.
- Causative organism: Usually *Herpes simplex virus 2* (90%), a double-stranded DNA virus. *Incubation*: 2–7 days after exposure.
- Primary episode may be asymptomatic; recurrence usually less painful, of shorter duration.
- Associated with fever, malaise, headache, arthralgias; local pain and edema, lymphadenopathy.
- Need to distinguish from genital herpes zoster (usually in older patients with dermatomal distribution) and candidiasis.



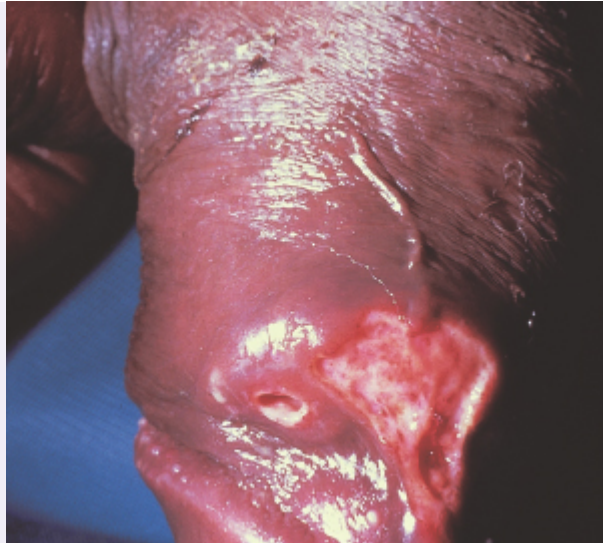

Chancroid

- **Appearance:** Red papule or pustule initially, then forms a painful deep ulcer with ragged nonindurated margins; contains necrotic exudate, has a friable base.
 - **Causative organism:** *Haemophilus ducreyi*, an anaerobic bacillus. **Incubation:** 3–7 days after exposure.
 - Painful inguinal adenopathy; suppurative buboes in 25% of patients.
 - Need to distinguish from: primary syphilis; genital herpes simplex; lymphogranuloma venereum, granuloma inguinale from *Klebsiella granulomatis* (both rare in the United States).
-

Table 20-2. Abnormalities of the Penis and Scrotum



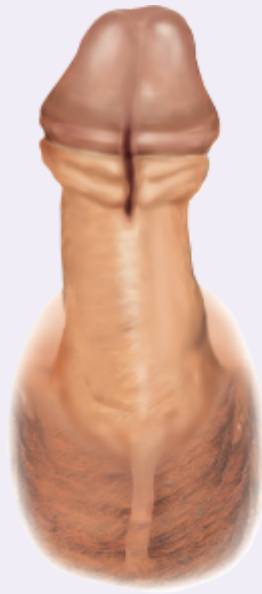

Hypospadias

A congenital displacement of the urethral meatus to the inferior surface of the penis. The meatus may be subcoronal, midshaft, or at the junction of the penis and scrotum (penoscrotal).



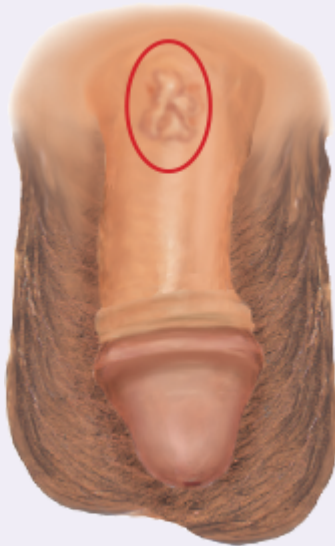

Peyronie Disease

Palpable, nontender, hard plaques are found just beneath the skin, usually along the dorsum of the penis. The patient complains of curved, painful erections.



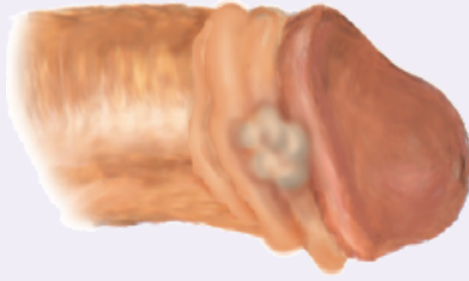

Carcinoma of the Penis

An indurated nodule or ulcer that is usually nontender. Limited almost completely to men who are not circumcised, it may be masked by the prepuce. Any persistent penile sore is suspicious.



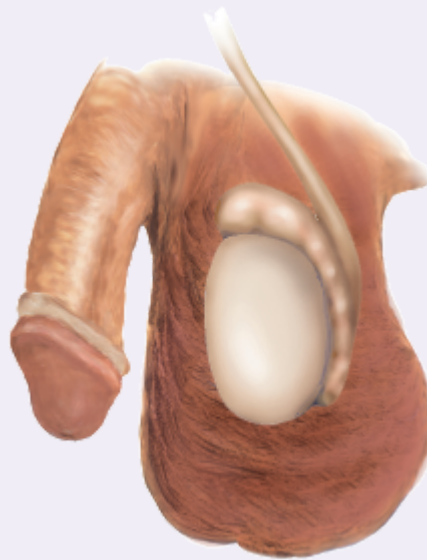

Scrotal Edema

Pitting edema may make the scrotal skin taut; seen in heart failure, liver failure, or nephrotic syndrome.



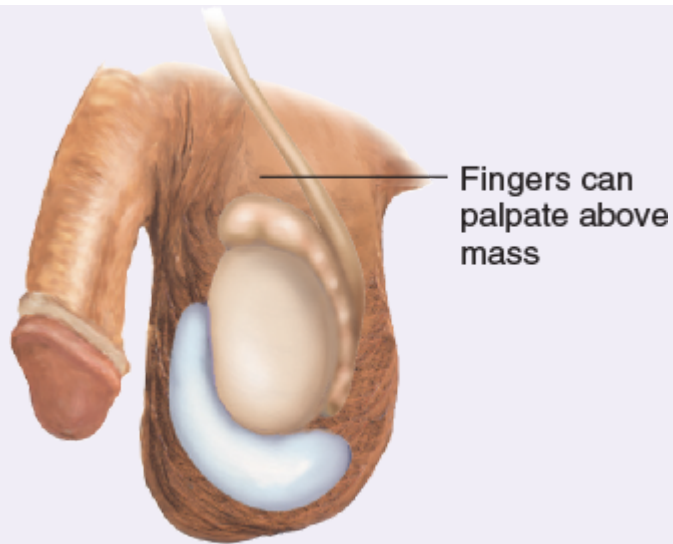

Hydrocele

A nontender, fluid-filled mass within the tunica vaginalis. It transilluminates, and the examining fingers can palpate above the mass within the scrotum.



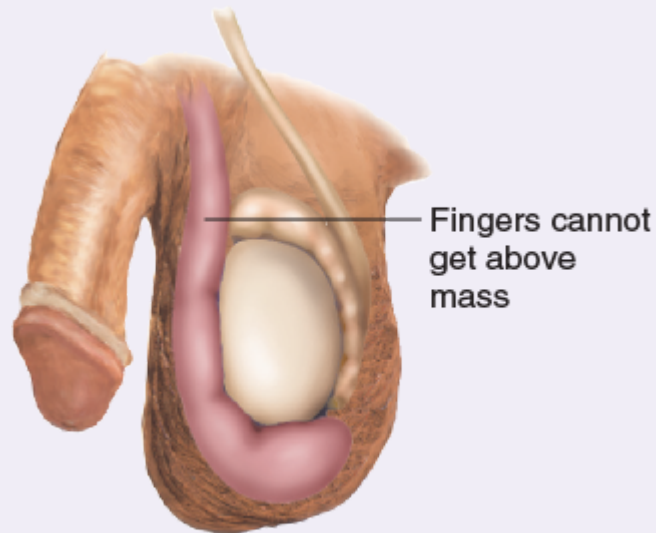

Scrotal Hernia

Usually an indirect inguinal hernia that comes through the external inguinal ring, so the examining fingers cannot get above it within the scrotum.

Table 20-3. Abnormalities of the Testis



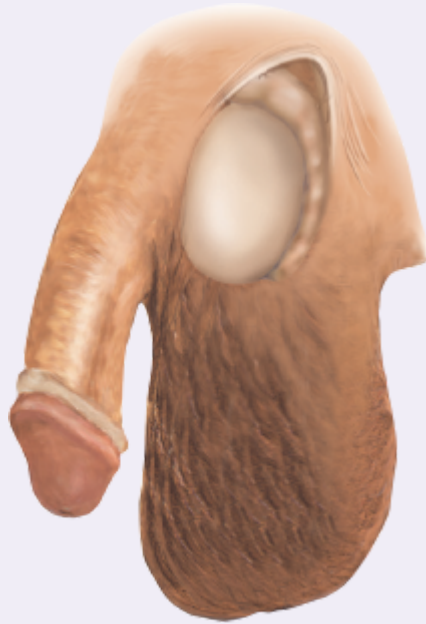

Cryptorchidism

The testis is atrophied and lies outside the scrotum in the inguinal canal, abdomen, or near the pubic tubercle; it may also be congenitally absent. There is no palpable testis or epididymis in the unfilled scrotum. Cryptorchidism, even with surgical correction, markedly raises the risk of testicular cancer.²⁴



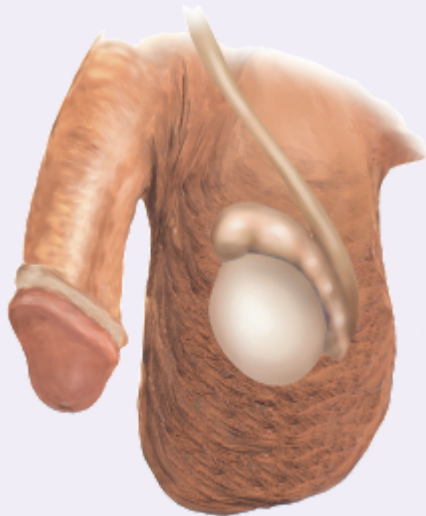

Small Testis

In adults, testicular length is usually ≤ 3.5 cm. Small firm testes usually ≤ 2 cm suggest Klinefelter syndrome. Small soft testes suggesting atrophy are seen in cirrhosis, myotonic dystrophy, use of estrogens, and hypopituitarism; may also follow severe orchitis.



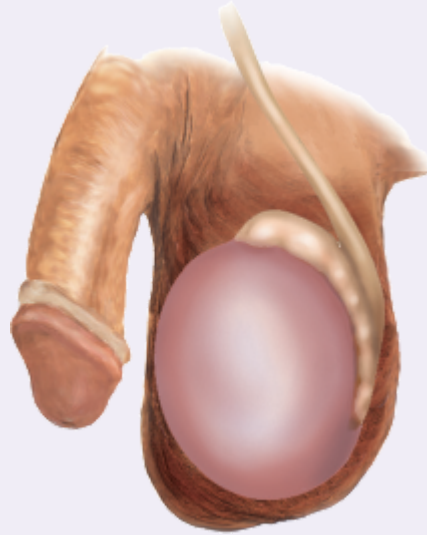

Acute Orchitis

The testis is acutely inflamed, painful, tender, and swollen. It may be difficult to distinguish from the epididymis. The scrotum may be reddened. Seen in mumps and other viral infections; usually unilateral.



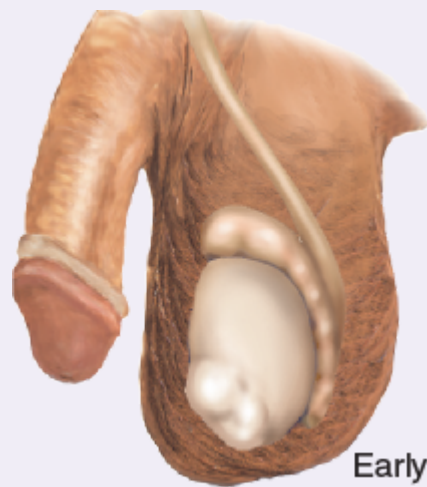

Tumor of the Testis

Usually appears as a painless nodule. Any nodule within the testis warrants investigation for malignancy.



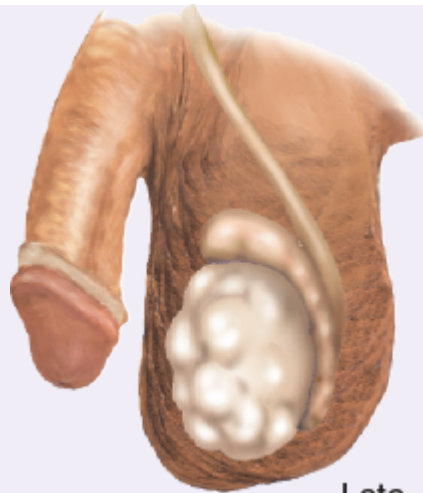

Late

As a testicular neoplasm grows and spreads, it may seem to replace the entire organ. The testicle characteristically feels heavier than normal.

Table 20-4. Abnormalities of the Epididymis and Spermatic Cord



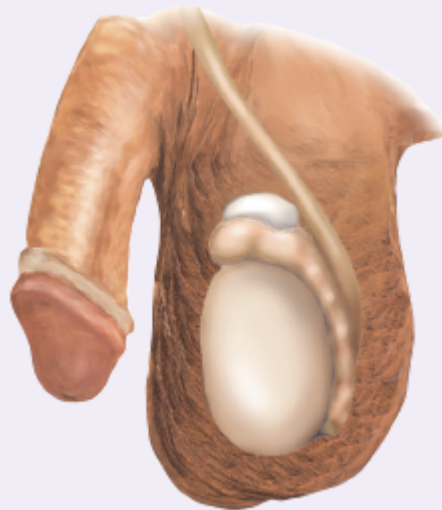

Spermatocele and Cyst of the Epididymis

A painless, movable cystic mass just above the testis suggests a spermatocele or an epididymal cyst. Both transilluminate. The former contains sperm, and the latter does not, but they are clinically indistinguishable.



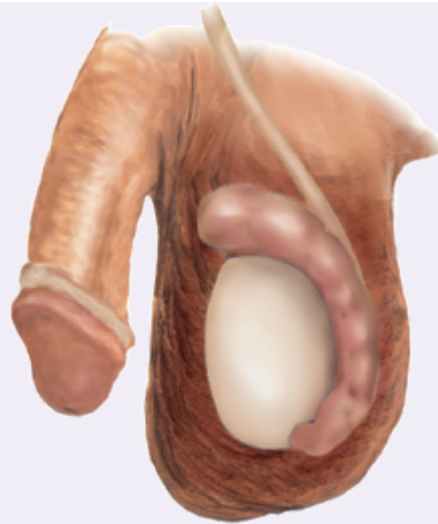

Acute Epididymitis

An acutely inflamed epididymis is indurated, swollen, and notably tender, making it difficult to distinguish from the testis. The scrotum may be reddened and the vas deferens inflamed. Causes include infection from *Neisseria gonorrhoeae*, *Chlamydia trachomatis* (younger adults), *Escherichia coli*, and *Pseudomonas* (older adults); trauma; and autoimmune disease. Barring urinary symptoms, urinalysis is often negative.



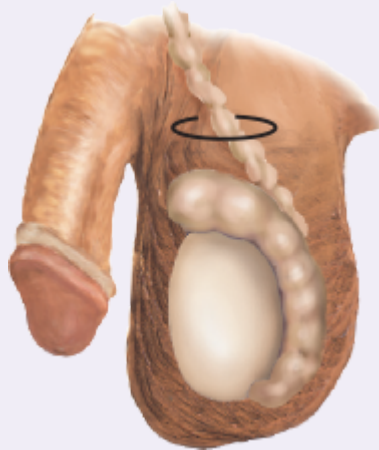

Tuberculous Epididymitis

The chronic inflammation of tuberculosis produces a firm enlargement of the epididymis, which is sometimes tender, with thickening or beading of the vas deferens.



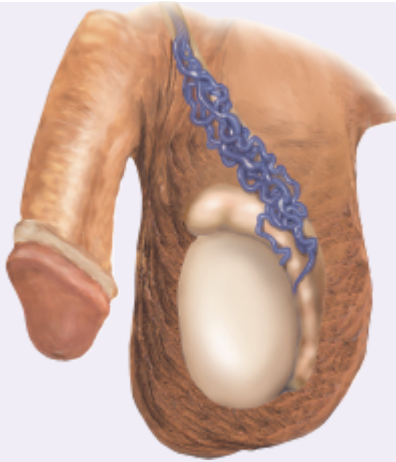

Varicocele of the Spermatic Cord

Varicocele refers to gravity-mediated varicose veins of the spermatic cord, usually found on the left. It feels like a soft “bag of worms” in the spermatic cord above the testis, and if prominent, appears to distort the contours of the scrotal skin. A varicocele collapses in the supine position, so examination should be both supine and standing. If the varicocele does not collapse when the patient is supine, suspect a left spermatic vein obstruction within the abdomen.




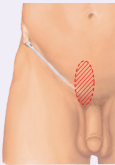

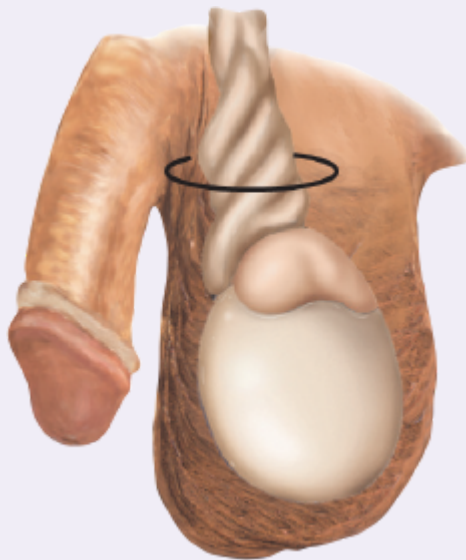

Testicular Torsion

Torsion, or twisting, of the testicle on its spermatic cord produces an acutely painful, tender, and swollen organ that is often retracted upward in the scrotum. The cremasteric reflex is nearly always absent on the affected side in boys or men with testicular torsion, though this can be difficult to assess during acute pain episodes. If the presentation is delayed, the scrotum becomes red and edematous. There is no associated urinary infection. Torsion is most common in neonates and adolescents but can occur at any age. It is a surgical emergency because of obstructed circulation and requires urgent surgical consultation.

Table 20-5. Course, Presentation, and Differentiation of Hernias in the Groin



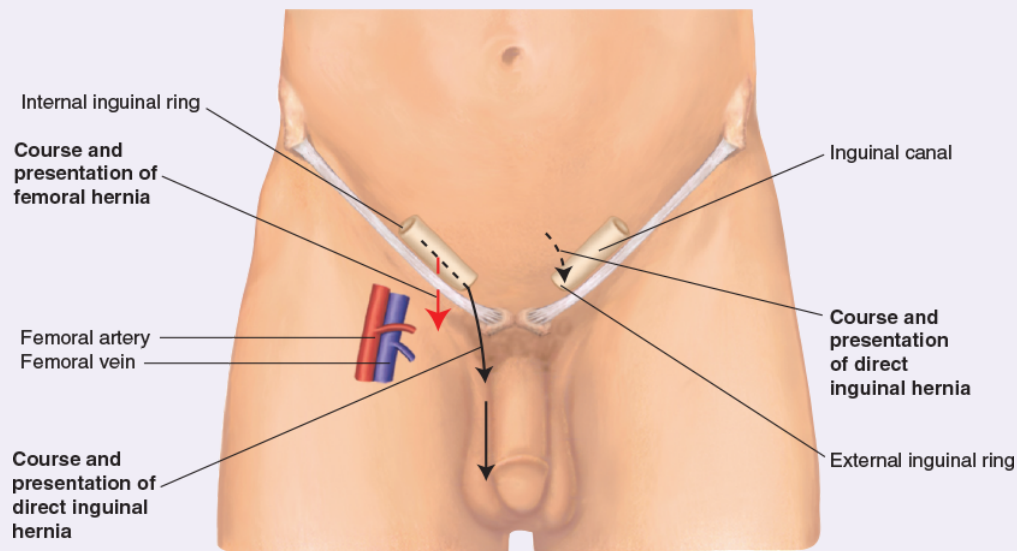

Inguinal Hernias

	Indirect	Direct	Femoral Hernias
			
Frequency, Age, and Sex	Most common, all ages and sexes. Often in children; may occur in adults.	Less common. Usually in men older than 40 yrs; rare in women.	Least common. More common in women than in men.
Point of Origin	Above inguinal ligament, near its midpoint (the internal inguinal ring).	Above inguinal ligament, close to the pubic tubercle (near the external inguinal ring).	Below the inguinal ligament; appears more lateral than an inguinal hernia. Can be hard to

			differentiate from lymph nodes.
Course	Often into the scrotum.	Rarely into the scrotum.	Never into the scrotum.
<i>(Examining finger in inguinal canal during coughing or straining)</i>	The hernia comes down the inguinal canal and touches the fingertip.	The hernia bulges anteriorly and pushes the side of the finger forward.	The inguinal canal is empty.

REFERENCES

1. Turner D, Driemeyer W, Nieder T, et al. How much sex do medical students need? A survey of the knowledge and interest in sexual medicine of medical students. *Psychother Psychosom Med Psychol.* 2014;64:452–457.
2. Lapinski J, Sexton P. Still in the closet: the invisible minority in medical education. *BMC Med Educ.* 2014;14:171.
3. Moll J, Krieger P, Moreno-Walton L, et al. The prevalence of lesbian, gay, bisexual, and transgender health education and training in emergency medicine residency programs: what do we know? *Acad Merg Med.* 2014;21:608–611.
4. Sack S, Drabant B, Perrin E. Communicating about sexuality: an initiative across the core clerkships. *Acad Med.* 2002;77:1159–1160.
5. Rutherford K, McIntyre J, Daley A, et al. Development of expertise in mental health service provision for lesbian, gay, bisexual and transgender communities. *Med Educ.* 2012;46:903–913.
6. Centers for Disease Control and Prevention. 2015 Sexually transmitted diseases treatment guidelines. Updated January 25, 2017. Available at <https://www.cdc.gov/std/tg2015/default.htm>. Accessed July 29, 2018.
7. Final recommendation statement: Chlamydia and gonorrhea: Screening. U.S. Preventive services task force. December 2016. Available at <https://www.uspreventiveservicestaskforce.org/Page/Document/RecommendationStatementFinal/chlamydia-and-gonorrhea-screening>. Accessed July 29, 2018.
8. Final update summary: Human Immunodeficiency Virus (HIV) Infection: Screening. U.S. Preventive services task force. September 2016. Available at <https://www.uspreventiveservicestaskforce.org/Page/Document/UpdateSummaryFinal/human-immunodeficiency-virus-hiv-infection-screening>. Accessed July 29, 2018.
9. Skarbinski J, Rosenberg E, Paz-Bailey G, et al. Human Immunodeficiency virus transmission at each step of the care continuum in the United States. *JAMA Intern Med.* 2015;175:588–596.
10. Meanley S, Gale A, Harmell C, et al. The role of provider interactions on comprehensive sexual healthcare among young men who have sex with men. *AIDS Educ Prev.* 2015;27:15–26.
11. Montgomery JS, Bloom DA. The diagnosis and management of scrotal masses. *Med Clin North Am.* 2011;95:235–244.

12. McIntosh A, Hutchinson A, Roberts A, et al. Evidence-based management of groin hernia in primary care—a systematic review. *Fam Pract.* 2000;17(5):442–447.
13. van den Berg JC, de Valois JC, Go PM, et al. Detection of groin hernia with physical examination, ultrasound, and MRI compared with laparoscopic findings. *Invest Radiol.* 1999;34(12):739–743.
14. Miserez M, Peeters E, Aufenacker T, et al. Update with level 1 studies of the European Hernia Society guidelines on the treatment of inguinal hernia in adult patients. *Hernia.* 2014;18:151–163.
15. Kraft BM, Kolb H, Kuckuk B, et al. Diagnosis and classification of inguinal hernias. *Surg Endosc.* 2003;17:2021–2024.
16. Siegel RL, Miller KD, Jemal A. Cancer statistics, 2018. *CA Cancer J Clin.* 2018;68(1):7–30.
17. Simons MP, Aufenacker T, Bay-Nielsen M, et al. European Hernia Society guidelines on the treatment of inguinal hernia in adult patients. *Hernia.* 2009;13:343–403.
18. U.S. Preventive Services Task Force. Screening for testicular cancer: U.S. Preventive Services Task Force reaffirmation recommendation statement. *Ann Intern Med.* 2011;154(7):483–486.
19. Noone AM, Howlader N, Krapcho M, et al., eds. *SEER Cancer Statistics Review*. Bethesda, MD: National Cancer Institute; 1975–2015. Available at https://seer.cancer.gov/csr/1975_2015/, based on November 2017 SEER data submission, posted to the SEER website, April 2018. Accessed July 29, 2018.
20. U.S. National Library of Medicine, National Institutes of Health. Medlineplus—Testicular self-exam. Updated August 26, 2017. Available at <http://www.nlm.nih.gov/medlineplus/ency/article/003909.htm>. Accessed July 29, 2018.
21. American Cancer Society. Key statistics for testicular cancer. Updated May 17, 2018. Available at <https://www.cancer.org/cancer/testicular-cancer/about/key-statistics.html>. Accessed July 29, 2018.
22. PDQ® Screening and Prevention Editorial Board. *PDQ Testicular Cancer Screening*. Bethesda, MD: National Cancer Institute. Updated March 7, 2018. Available at: <https://www.cancer.gov/types/testicular/hp/testicular-screening-pdq>. Accessed on July 29, 2018.
23. American Cancer Society. Available at <https://www.cancer.org/cancer/testicular-cancer/detection-diagnosis-staging/detection.html>. Updated May 17, 2018. Accessed on July 29, 2018.
24. Kolon TF, Herndon CD, Baker LA, et al; American Urological Association. Evaluation and treatment of cryptorchidism: AUA guideline. *J Urol.* 2014;192:337–345.

CHAPTER 21

Female Genitalia

The Bates' suite offers these additional resources to enhance learning and facilitate understanding of this chapter:

- *Bates' Pocket Guide to Physical Examination and History Taking*, 9th edition
- *Bates' Visual Guide to Physical Examination* (Vol. 15: Female Genitalia, Anus, and Rectum)
- thePoint online resources, for students and instructors:
<http://thepoint.lww.com>

ANATOMY AND PHYSIOLOGY

Begin by reviewing the anatomy of the external female genitalia and the internal structure of the female pelvic organs.

Vulva

Vulva is the collective term for the external part of the female genitalia (Fig. 21-1). It consists of the *mons pubis*, a hair-covered fat pad overlying the symphysis pubis; the *labia majora*, rounded folds of adipose tissue forming the outer lips of the vagina; the *labia minora*, the thinner pinkish-red folds or inner lips that extend anteriorly to form the *prepuce*; and the *clitoris*. It also includes the *vestibule*, the boat-shaped fossa between the labia minora that surrounds the opening of the urethra, the *urethral meatus* anteriorly and the vaginal opening, the *introitus*, posteriorly. The vaginal opening may be partially occluded by a membrane, the *hymen*. The term *perineum* refers to the tissue between the introitus and the anus.

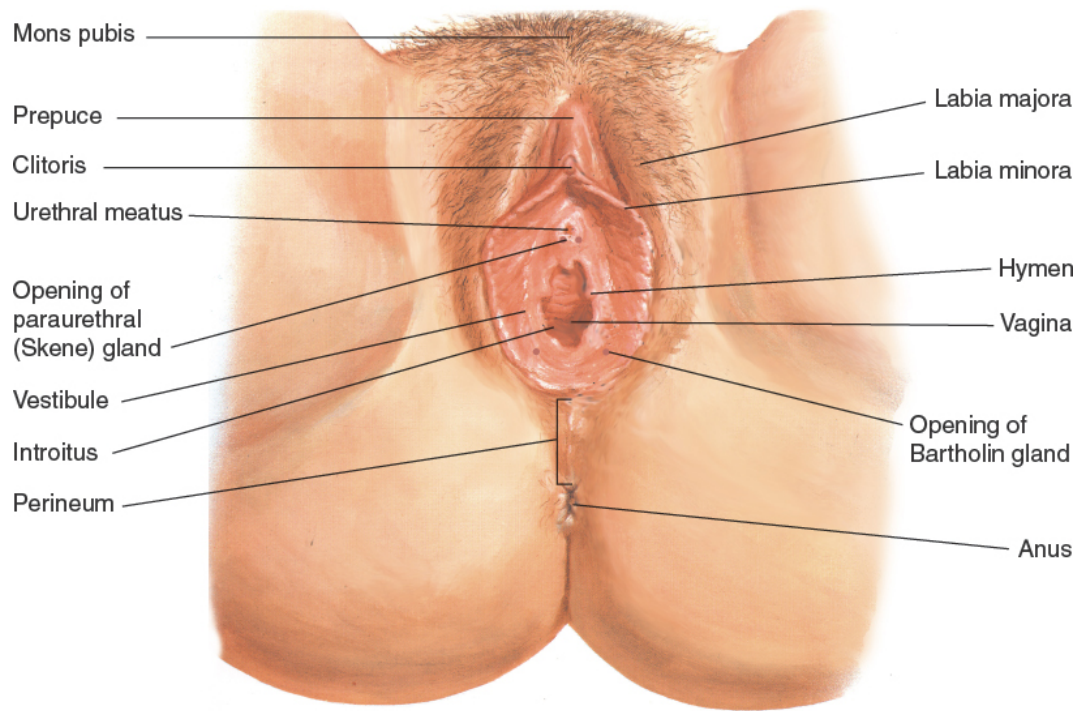

FIGURE 21-1. External female genitalia in the lithotomy position.

The openings of *Bartholin glands* are located posteriorly on both sides of the vaginal opening but are not usually visible ([Fig. 21-2](#)). The glands themselves are situated more deeply. Just posterior and adjacent to the urethral meatus on either side lie the openings of the *paraurethral (Skene) glands*.



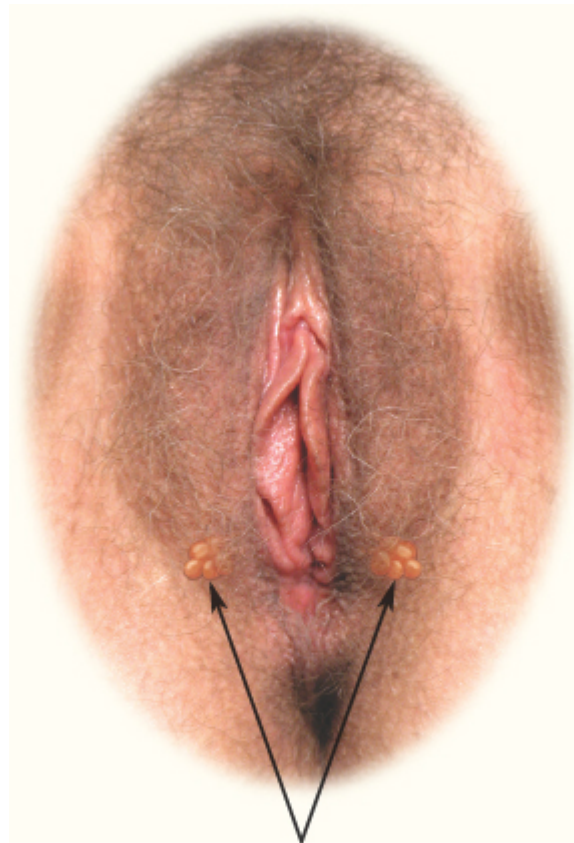

Location of
Bartholin glands

FIGURE 21-2. Bartholin glands.

See [Table 21-1](#), Lesions of the Vulva, p. 719, and [Table 21-2](#), Bulges and Swelling of the Vulva, Vagina, and Urethra, p. 720.

Vagina

The *vagina* is a musculomembranous tube extending upward and posteriorly between the urinary bladder and urethra and the rectum. Its upper third lies at a horizontal plane and terminates in the cup-shaped *fornix*. The vaginal mucosa lies in transverse folds, or *rugae*.

The vaginal fornix lies at almost a right angle to the *cervix*, a firm, collagenous cylindrical organ with a central slit or depression, that is connected to the *uterus*, a thick-walled fibromuscular structure shaped like an inverted pear ([Fig. 21-3](#)). The cervix protrudes into the vagina, dividing

the upper vagina into three recesses, the *anterior*, *posterior*, and *lateral fornices*.

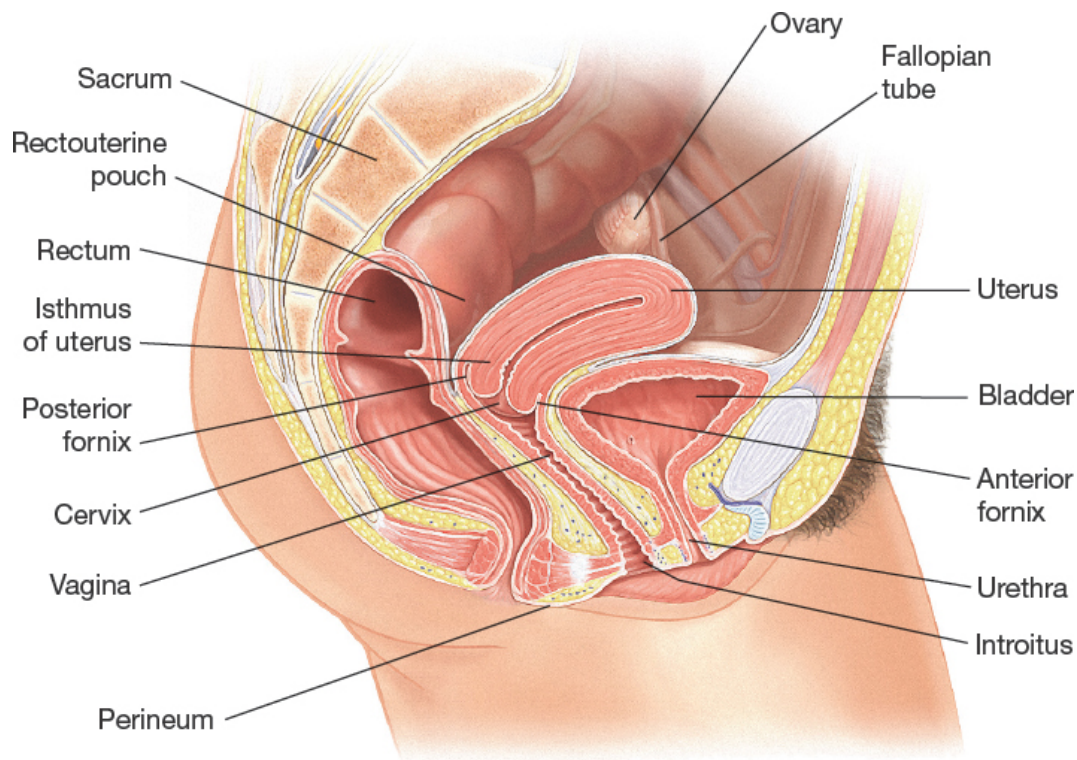

FIGURE 21-3. Pelvic anatomy, sagittal view.

Uterus

The vaginal surface of the cervix, the *ectocervix*, is seen easily with the help of a speculum (Fig. 21-4). At its center is a round, oval, or slit-like depression, the *external os* of the cervix, which marks the opening into the endocervical canal. The ectocervix is covered by plushy red *columnar epithelium* that surrounds the os and lines the endocervical canal and by shiny pink *squamous epithelium* continuous with the vaginal lining. The *squamocolumnar junction* forms the boundary between these two types of epithelium. During puberty, the broad band of columnar epithelium encircling the os, called *ectropion*, is gradually replaced by squamous epithelium. The squamocolumnar junction migrates toward the os, creating the *transformation zone*.

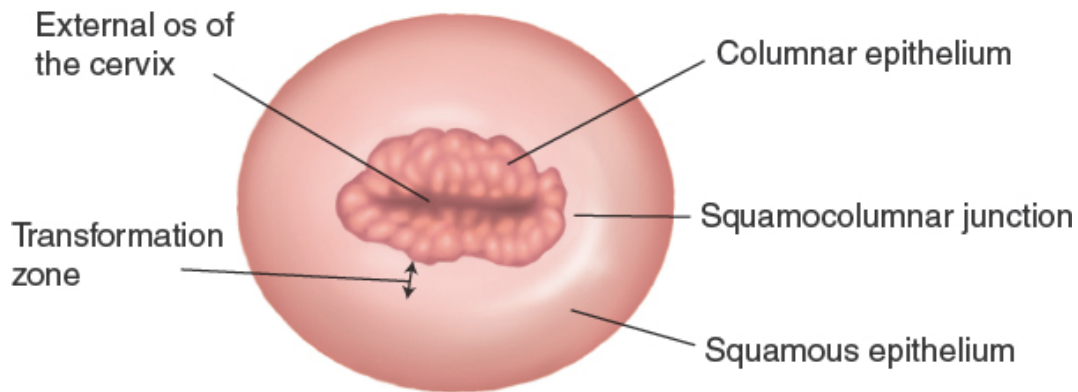

FIGURE 21-4. Cervical epithelia and transformation zone.

The squamocolumnar junction in the transformation zone is the area at risk for later dysplasia, which is sampled by the *Papanicolaou*, or *Pap*, smear.

The cervix connects to the *isthmus*, or the lower portion of the uterus. Superior to the isthmus is the body of the uterus called the *corpus* and the upper portion of the uterus called the *fundus*. The uterine walls contain three layers: the *perimetrium*, with its serosal coating from the perineum; the *myometrium* of distensible smooth muscle; and the *endometrium*, the adherent inner coating. The uterine cavity is lined by the endometrium and connects inferiorly to the endocervical canal.

Adnexa

The term *adnexa*, Latin for “appendages,” refers to the ovaries, fallopian tubes, and their supporting tissues. The two bilateral fallopian tubes insert into the uterine fundus. The *fallopian tube* has a fanlike tip, the *fimbria*, that extends to the *ovary* to each side of the uterus and collects the *oocyte* from the periovarian peritoneal cavity and conducts it to the uterine cavity (Fig. 21-5).

The two *ovaries* are almond-shaped glands that vary considerably in size but average approximately $3.5 \times 2 \times 1.5$ cm from adulthood through menopause. The ovaries are palpable on pelvic examination in roughly half of women during the reproductive years. Normally, the fallopian tubes are not palpable.

The ovaries have two primary functions: the production of oocytes and the secretion of hormones, including estrogen, progesterone, and testosterone. Increased hormonal secretion during puberty stimulates the growth of the uterus and its endometrial lining, enlargement of the vagina, thickening of the vaginal epithelium, and the development of *secondary sex characteristics*, including the breasts and pubic hair.

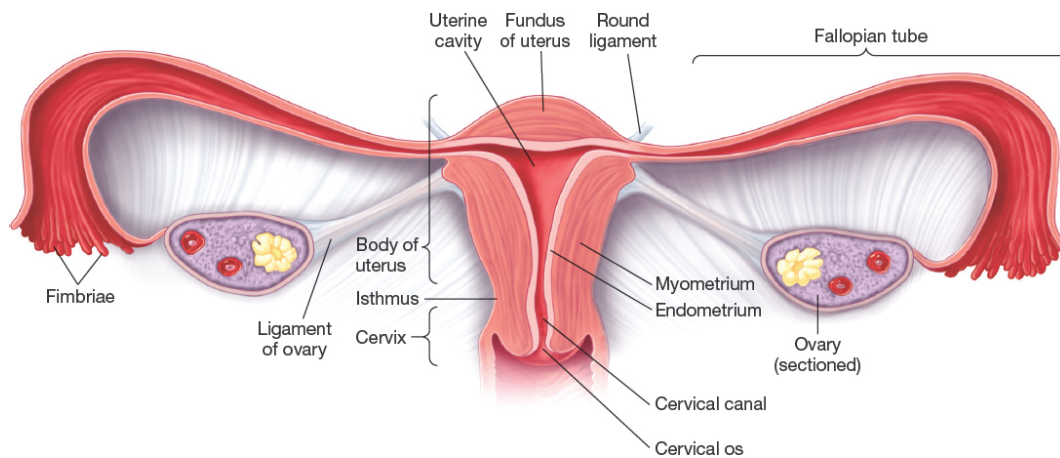

FIGURE 21-5. Uterus and adnexa, anterior cross-sectional view.

The area behind the uterus is in the shape of a cul-de-sac called the *rectouterine pouch (pouch of Douglas)*. You can palpate this area on rectovaginal examination.

The greater pelvis, protected by the bony wings of the ilia, contains the lower abdominal viscera, then narrows inferiorly at the lesser pelvis, which surrounds the pelvic cavity and the perineum. The anatomy and innervation of the pelvis and pelvic organs are complex, but they involve several common symptoms and disorders, so review the following text and figures carefully.^{1,2}

Pelvic Floor

The pelvic organs are supported by a sling of tissues composed of muscle, ligaments, and endopelvic fascia called the *pelvic floor*, which helps support the pelvic organs above the outlet of the lesser pelvis (Fig. 21-6). Pelvic floor muscles also aid in sexual function (*orgasm*), urinary and fecal

continence, and stabilization of connecting joints. The pelvic floor consists of the pelvic diaphragm and the perineal membrane.

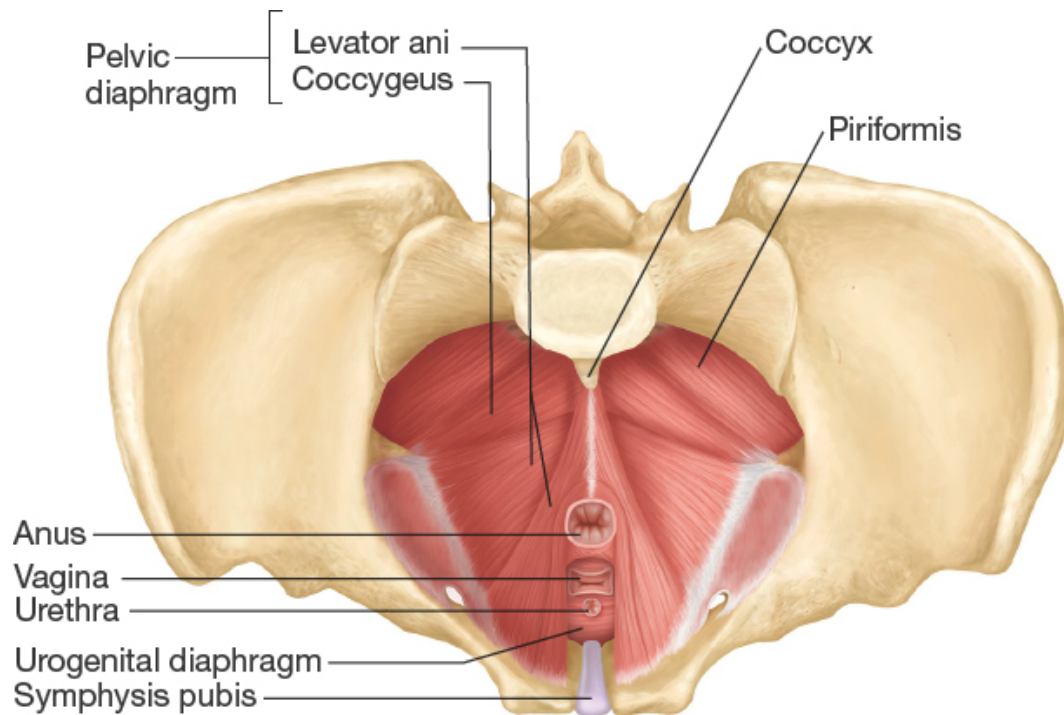

FIGURE 21-6. Pelvis and the pelvic floor, superior view.

Weakness of the pelvic floor muscles may cause pain; urinary incontinence; fecal incontinence; and prolapse of the pelvic organs that can produce a *cystocele* (prolapse of the bladder into the vagina), *rectocele* (prolapse of the rectum into the vagina), or *enterocele* (prolapse of the bowel into the vagina).

See [Table 21-2](#), *Bulges and Swelling of the Vulva, Vagina, and Urethra*, p. 720.

- The *pelvic diaphragm* separates the pelvic cavity from the perineum and consists of the *levator ani* and the *coccygeal muscles*, which attach to the inner surface of the lesser pelvis.
- The *perineal membrane* is a triangular sheet of fibromuscular tissue that contains the bulbocavernosus and ischiocavernosus muscles, the superficial transverse perineal body, and the external anal sphincter. This

membrane spans the *anterior triangle* that anchors the urethra, the vagina, and perineal body to the ischiopubic rami.

- The urethra, vagina, and anorectum pass through the key-like opening in the center of the pelvic diaphragm, the *urogenital (levator) hiatus*.
- Inferior to the pelvic diaphragm is the third supporting structure, the *deep urogenital diaphragm*. This diaphragm includes the external urethral sphincter; the urethra; and the supporting deep transverse perineal muscle, which runs from the inferior ischium to the midline. Note the structures of the *posterior triangle*, principally the external anal sphincter muscle that encircles the rectum and the internal anal sphincter.
- The pelvic diaphragm is innervated by the sacral nerve roots S3 to S5. The perineal membrane and the urogenital diaphragm are innervated by the pudendal nerve.

Loss of urethral support contributes to stress incontinence.
Weakness of the perineal body from childbirth predisposes to rectoceles and enteroceles.

Lymphatics

Lymph from the vulva and lower vagina drains into the inguinal nodes. Lymph from the internal genitalia, including the upper vagina, flows into the pelvic and abdominal lymph nodes, which are not palpable.

HEALTH HISTORY: GENERAL APPROACH

Adopt a systematic approach each time you obtain a patient's obstetrical and gynecologic history. It is important to obtain the history in a relaxed and private setting because discussions related to obstetrical and gynecologic issues may be difficult for some women. The history should be obtained with the patient fully clothed, particularly if you are meeting her for the first time. Ideally, the patient should be interviewed alone unless the patient specifically requests the presence of a caregiver, friend, or family member. Exceptions may also be made for children, adolescents, and women with cognitive impairments. However, even in these circumstances, it is desirable

for the patient to have time to speak with you privately. In order to increase a patient's level of comfort, questions should be asked in an open-ended and nonjudgmental way. You may want to review effective communication and interpersonal skills as described in [Chapter 2](#), Interviewing, Communication, and Interpersonal Skills, pp. 59–68.

Common or Concerning Symptoms

- Menarche and menstruation
- Abnormal bleeding
- Menopause
- Pelvic pain—acute and chronic
- Vulvovaginal symptoms
- Sexually transmitted infections (STIs) (see [Chapter 6](#), Health Maintenance and Screening)
- Sexual health (see [Chapter 3](#), Health History)
- Pregnancy (see [Chapter 26](#), Pregnant Woman)

Questions about *menarche*, *menstruation*, and *menopause* provide an opportunity to explore the patient's concerns and her attitude about her body. Learn to describe menstrual patterns, using the terms in [Box 21-1](#).

Box 21-1. Menstrual History—Helpful Definitions

- **Menarche**—onset of menses
- **Dysmenorrhea**—pain with menses, often with bearing down, aching, or cramping sensation in the lower abdomen or pelvis
- **Premenstrual syndrome (PMS)**—a cluster of emotional, behavioral, and physical symptoms occurring 5 d before menses for three consecutive cycles
- **Amenorrhea**—absence of menses
- **Abnormal uterine bleeding**—bleeding between menses; includes infrequent, excessive, prolonged, or postmenopausal bleeding
- **Menopause**—absence of menses for 12 consecutive months, usually occurring between ages 48 and 55 yrs
- **Postmenopausal bleeding**—bleeding occurring 6 mo or more after cessation of menses

Menarche and Menses

Despite variations worldwide and within the U.S. population, median age at menarche has remained relatively stable—between 12 and 13 years—across well-nourished populations in developed countries.^{3,4} Adolescent girls in the United States usually begin menstruation between ages 9 and 16 years, and it often takes ≥ 1 year for **menstrual cycles** to settle into a regular pattern. Environmental factors, including socioeconomic conditions, nutrition, and access to preventive health care, may influence the timing and progression of puberty.⁵ The interval between periods ranges roughly from 24 to 32 days; menstrual flow lasts from 3 to 7 days.

For the menstrual history, ask the patient her age at **menarche**, when her menses began. Ask when her *last menstrual period (LMP)* occurred, and, if possible, the one before that, called the *prior menstrual period (PMP)*. How often does she have periods, as measured by the interval between the first day of two successive periods? How regular or irregular are they? How long do they last? How heavy is the flow? Is it lighter or heavier than usual? What color is it? Flow can be assessed roughly by the number of pads or tampons used daily. Because women differ in their definitions of heavy, moderate, or light flow, ask the patient whether she usually soaks a pad or tampon, or spots it lightly. Further, does she use a pad and tampon at the same time? Does she have any bleeding between periods? Or after intercourse?

The dates of previous menstrual periods provide clues to possible pregnancy or menstrual irregularities.

Dysmenorrhea.

Dysmenorrhea, or pain with menses, is reported by almost half of women patients. Ask if the patient has any discomfort or pain before or during her periods. If so, what is it like, how long does it last, and does it interfere with usual activities? Are there other associated symptoms? Dysmenorrhea may be *primary*, without an organic cause, or *secondary*, with an organic cause.

Primary dysmenorrhea results from increased prostaglandin production during the luteal phase of the menstrual cycle, when estrogen and progesterone levels decline.

Causes of secondary dysmenorrhea include endometriosis, **adenomyosis** (endometriosis in the muscular layers of the uterus), **pelvic inflammatory disease (PID)**, and **endometrial polyps**.

Premenstrual Syndrome.

Premenstrual syndrome (PMS) includes emotional and behavioral symptoms such as depression, angry outbursts, irritability, anxiety, confusion, crying spells, sleep disturbance, poor concentration, and social withdrawal.⁶ Ask about signs such as bloating and weight gain, swelling of the hands and feet, and generalized aches and pains. *Criteria for diagnosis* are symptoms and signs in the 5 days prior to menses for at least three consecutive cycles, cessation of symptoms and signs within 4 days after onset of menses, and interference with daily activities.

Amenorrhea.

Amenorrhea refers to the absence of periods. Absence of ever initiating periods is *primary amenorrhea*; cessation of periods after they have been established is *secondary amenorrhea*. Pregnancy, lactation, and menopause are physiologic causes of secondary amenorrhea.

Other causes of secondary amenorrhea include low body weight from any condition, including malnutrition, anorexia nervosa, stress, chronic illness, and hypothalamic–pituitary–ovarian dysfunction.

Abnormal Bleeding

Ask about any *abnormal bleeding*. “Do you have periods where the bleeding is quite heavier (or the duration is longer than usual (**menorrhagia**)?” “Do you have bleeding or spotting in between your menstruation (**metrorrhagia**)?” “Do you have a combination of both (**menometrorrhagia**)?” The term **abnormal uterine bleeding** encompasses several of these patterns (Box 21-2).

Causes vary by age group and include pregnancy, cervical or vaginal infection or cancer, cervical or endometrial polyps or

hyperplasia, fibroids, bleeding disorders, and hormonal contraception or replacement therapy.

Box 21-2. Patterns of Abnormal Bleeding

- Polymenorrhea, or less than 21-day intervals between menses
- Oligomenorrhea, or infrequent bleeding
- Menorrhagia, or excessive flow
- Metrorrhagia, or intermenstrual bleeding
- Postcoital bleeding

Unlike the normal dark red menstrual discharge, (menorrhagia) tends to be bright red and may include “clots” (not true fibrin clots).

Postcoital bleeding suggests cervical polyps or cancer or, in an older woman, atrophic vaginitis.

Menopause

Menopause typically occurs between ages 48 and 55 years, peaking at a median age of 51 years. It is defined as cessation of menses for 12 months, progressing through several stages of erratic cyclical bleeding. These stages of variable cycle length, often with vasomotor symptoms like hot flashes, flushing, and sweating, represent *perimenopause*. The ovaries stop producing estradiol and progesterone, and estrogen levels drop significantly, although some testosterone synthesis persists.⁷ Pituitary secretion of luteinizing hormone and follicle-stimulating hormone gradually becomes markedly elevated. Low levels of estradiol remain detectable due to conversion of adrenal steroids in peripheral adipose tissue.

During the menopausal transition, women may experience mood shifts; changes in self-image; hot flashes from vasomotor changes; accelerated bone loss; increases in total and low-density lipoprotein cholesterol; and vulvovaginal atrophy with vaginal drying, dysuria, and dyspareunia. Studies suggest that only vasomotor symptoms, vaginal symptoms, and trouble sleeping are consistently linked to menopause. Urinary symptoms may occur in the absence of infection, due to atrophy of the urethra and urinary trigone.

Women may ask about alternative compounds and botanicals for relief of menopause-related symptoms. Most are poorly studied and not proven to be beneficial. Estrogen replacement relieves symptoms but poses other health hazards.⁸ Relatively few medications have been shown to affect symptoms (see p. 704).

Ask a middle-aged or older woman if she has stopped menstruating. When? Continue with “How do (did) you feel about not having your periods anymore?” “Has this affected your life in either a positive or negative way?” Did any symptoms accompany her transition to menopause?

Some women may have stopped menstruating before the age of 40 years. This “early menopause” (**premature ovarian failure**) is characterized by symptoms similar to menopause such as hot flashes, no period, and vaginal dryness. The average age of early onset is 27 years.

Always be sure to ask about any bleeding or spotting after menopause as this may be an early sign of cancer.

Causes of **postmenopausal bleeding** include endometrial cancer, hormone replacement therapy (HRT), and uterine and cervical polyps.

Pelvic Pain—Acute and Chronic

Acute pelvic pain in menstruating adolescent girls and women warrants immediate attention. The differential diagnosis is broad but includes life-threatening conditions such as ectopic pregnancy, **ovarian torsion**, and appendicitis.

As you identify onset, timing, features of the pain, and associated symptoms, you will need to consider infectious, gastrointestinal (GI), and urinary causes. Be sure to ask about STIs, recent insertion of an intrauterine device (IUD), and any symptoms in the sexual partner. A careful pelvic examination, with attention to vital signs, and testing for pregnancy will help narrow your diagnosis and guide further testing.

The most common cause of acute pelvic pain is PID, followed by ruptured ovarian cyst and appendicitis.⁹ STIs and recent IUD insertion are red flags for PID. Always rule out **ectopic pregnancy** first with serum or urine testing and possible ultrasound.^{10,11}

Also consider *mittelschmerz*, which is typically a mild unilateral pain lasting for a few hours to a few days arising at midcycle from ovulation, ruptured ovarian cyst, or **tubo-ovarian abscess**.

Chronic pelvic pain refers to pain that lasts for more than 6 months and does not respond to treatment.¹² It accounts for approximately 10% of ambulatory referrals to gynecologists and 20% of hysterectomies.^{13,14} Risk factors are advancing age, prior pelvic surgery or trauma, parity and childbirth, clinical conditions (obesity, diabetes, multiple sclerosis, Parkinson disease), medications (anticholinergics, α -adrenergic blockers), and chronically increased intra-abdominal pressure (chronic obstructive pulmonary disease, chronic constipation, obesity).¹ Explore gynecologic, urologic, GI, musculoskeletal, and neurologic causes.¹³ The Pelvic Pain Assessment Form of the International Pelvic Pain Society, which includes screening questions for depression and physical and sexual abuse, as well as a pain map that women complete, is a helpful resource.¹⁴ Asking the woman to keep a daily pain journal, noting any changes in situational, dietary, or seasonal conditions, may also be useful.

Endometriosis, from retrograde menstrual flow and extension of the uterine lining outside the uterus, affects 50% to 60% of women and girls with pelvic pain.¹⁵ Other causes include PID; adenomyosis; and **fibroids**, which are tumors in the uterine wall or submucosal or subserosal surfaces arising from the smooth muscle cells of the myometrium.

Chronic pelvic pain is a red flag for a history of sexual abuse. Also consider pelvic floor spasm from myofascial pain with trigger points on examination (see pp. 704–705).

Vulvovaginal Symptoms

The most common vulvovaginal symptoms are *vaginal discharge* and *itching*. If the patient reports a discharge, inquire about its amount, color, consistency, and odor. Ask about any local *sores* or *lumps* in the vulvar area. Are they painful? Because patients vary in their understanding of anatomical terms, be prepared to try alternative phrasing such as “Any itching (or other symptoms) near your vagina?...between your legs?...where you urinate?”

See Table 21-1, Lesions of the Vulva, p. 719, and Table 21-3, Vaginal Discharge, p. 721.

PHYSICAL EXAMINATION: GENERAL APPROACH

Many students, providers, and patients feel uneasy during pelvic examinations. This is normal. Asking the patient’s permission to perform the examination shows courtesy, respect, and the expectation that the examination is collaborative. Explaining the steps of what you are about to do will also be greatly appreciated. For example: “I am going to carefully look at the outside of your vagina to note any abnormalities, then I will use a speculum to look at the inside of your vagina and see your cervix.” “I will now take samples for the Pap smear and testing for gonorrhea and chlamydia.” “I will now take the speculum out to feel for the uterus and ovaries by placing two fingers in your vagina and a hand on your abdomen to sandwich carefully your uterus and ovaries between my hands.” Helping the patient to relax is essential for an adequate examination. *Always wear gloves*, both during the examination and when handling equipment and specimens. Plan ahead, so that any needed equipment and culture media are readily at hand.

For patients younger than 21 years, pelvic examinations should only be performed when indicated by the medical history. *No evidence supports the routine internal examination of the healthy, asymptomatic patient before age 21 years*, although it is recognized that pelvic pathology can be identified by a pelvic examination on an asymptomatic patient. For patients younger than 21 years with problems, such as menstrual disorders, vaginal discharge, or pelvic pain, an internal examination may be necessary. Male examiners should be accompanied by female chaperones. Female examiners should also

be assisted if the patient is physically or emotionally disturbed, or if help is needed with the examination. [Box 21-3](#) provides tips for patients and clinicians to achieve a successful examination.

Box 21-3. Tips for a Successful Female Genitalia Examination

Patient	Examiner
<ul style="list-style-type: none">▪ Avoids intercourse, douching, or use of vaginal suppositories for 24 to 48 hrs before examination▪ Empties her bladder before the examination▪ Lies supine, with head and shoulders elevated, and arms at her sides or folded across the chest to enhance eye contact and reduce tightening of abdominal muscles	<ul style="list-style-type: none">▪ Obtains permission; selects chaperone▪ Explains each step of the examination in advance▪ Drapes the patient from midabdomen to knees; depresses the drape between the knees to provide eye contact with patient▪ Avoids unexpected or sudden movements▪ Chooses a speculum that is the correct size▪ Warms the speculum with tap water▪ Monitors the comfort of the examination by watching the patient's face and obtaining verbal feedback▪ Uses excellent but gentle technique, especially when inserting the speculum (see p. 699)

Positioning

Drape the patient appropriately and then assist her into the lithotomy position. Place one heel, then the other into the foot holders. She may be more comfortable in socks or shoes than bare feet. Then ask her to slide all the way down the examining table until her buttocks extend slightly beyond the edge. Her thighs should be flexed, abducted, and externally rotated at the hips. Make sure her head is supported with a pillow.

Examining Equipment

Assemble the equipment below, and review the supplies and procedures of your own facility before taking cultures and other samples. You will need:

- A movable source of good light
- A vaginal speculum of appropriate size
- Water-soluble lubricant

- Equipment for taking Pap smears, bacteriologic cultures and DNA probes, or other diagnostic testing materials, such as potassium hydroxide and normal saline

Vaginal specula are either made of metal or plastic and come in two basic shapes, named for Pedersen and Graves ([Fig. 21-7](#)). Both are available in small, medium, and large sizes. The medium Pedersen speculum is usually most comfortable for women who are sexually active. The narrow-bladed *Pedersen* speculum is best for the patient with a small introitus, such as a virgin or an elderly woman. The *Graves* specula are best for parous women with vaginal prolapse.

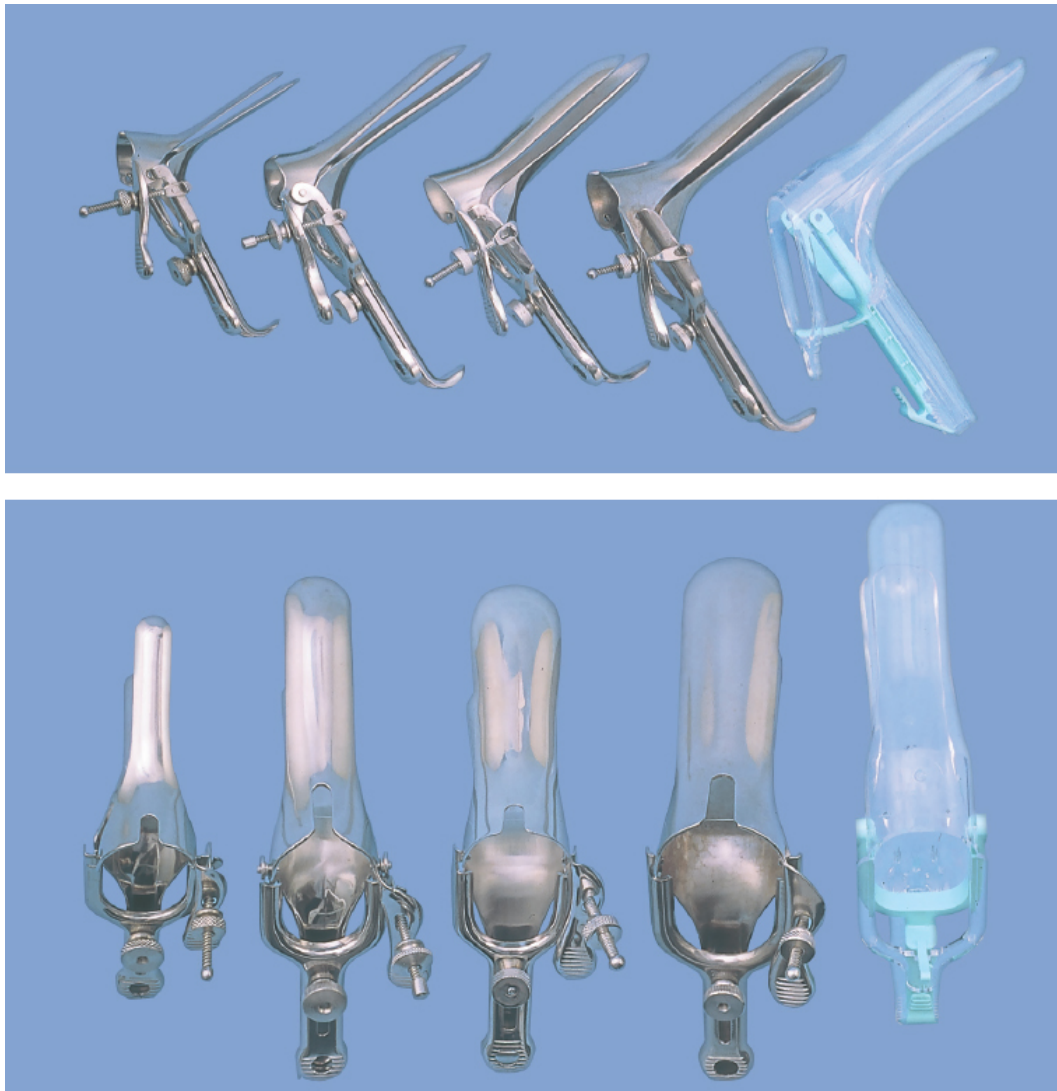

FIGURE 21-7. Specula, from left to right: small metal Pedersen, medium metal Pedersen, medium metal Graves, large metal Graves, and large plastic Pedersen.

Before using a speculum, practice opening and closing its blades, locking the blades in an open position, and releasing them again.

The instructions in this chapter apply to a metal speculum; you can easily adapt them to a plastic speculum by handling it before use. When using a plastic speculum, warn the patient that it typically makes a loud click and may pinch when locked or released, causing discomfort.

TECHNIQUES OF EXAMINATION

Key Components of the Female Genitalia Examination

- Perform an external examination:
 - Assess sexual maturity (if adolescent).
 - Inspect the mons pubis, labia, perineum (inflammation, ulceration, discharge, swelling, nodules, any lesions).
- Perform an internal examination:
 - Inspect the cervix (color, position, surface characteristics, any ulcerations, nodules, masses, bleeding, discharge).
 - Inspect the vagina (masses, lesions, or abnormal discharge or bleeding).
- Perform a bimanual examination:
 - Palpate the cervix (position, shape, consistency, regularity, mobility, tenderness).
 - Palpate the uterus (size, shape, consistency, mobility, any tenderness or masses).
 - Palpate the ovaries (size, shape, consistency, mobility, any tenderness).
 - Assess the pelvic floor muscles (strength and tenderness).
- Perform a rectovaginal examination (if indicated).

External Examination

Assess the Sexual Maturity of an Adolescent Patient.

You can assess pubic hair during either the abdominal or the pelvic examination. Note its characteristics and distribution, and rate it according to the Tanner stages, described on p. 1048.

Delayed puberty is often familial or related to chronic illness. It may also reflect disorders of the hypothalamus, anterior pituitary gland, or ovaries.

Examine the External Genitalia.

Position yourself comfortably and let the patient know beforehand that you will be touching her genital area. Inspect the mons pubis, labia, and perineum. Separate the labia and inspect:

Excoriations or itchy, small, red maculopapules suggest *pediculosis pubis* (lice or “crabs”), often found at the bases of the pubic hairs.

- Labia minora

- Clitoris

An enlarged clitoris is seen in masculinizing endocrine disorders.

- Urethral meatus

Inspect for urethral caruncle, prolapse of the urethral mucosa (p. 720), and tenderness in interstitial cystitis.

- Vaginal opening, or introitus

Note any inflammation, ulceration, discharge, swelling, or nodules. Palpate any lesions.

For descriptions of herpes simplex, Behçet disease, syphilitic chancre, and epidermoid cyst, see [Table 21-1, Lesions of the Vulva](#), p. 719.

- If the patient reports labial swelling, examine the Bartholin glands. Insert your index finger into the vagina near the posterior introitus ([Fig. 21-8](#)). Place your thumb outside the posterior part of the labium majus. Palpate each side in turn, at approximately the “4-o’clock” and “8-o’clock” positions, between your finger and thumb, checking for swelling or tenderness. Note any discharge exuding from the duct opening of the gland. If any is present, culture it.



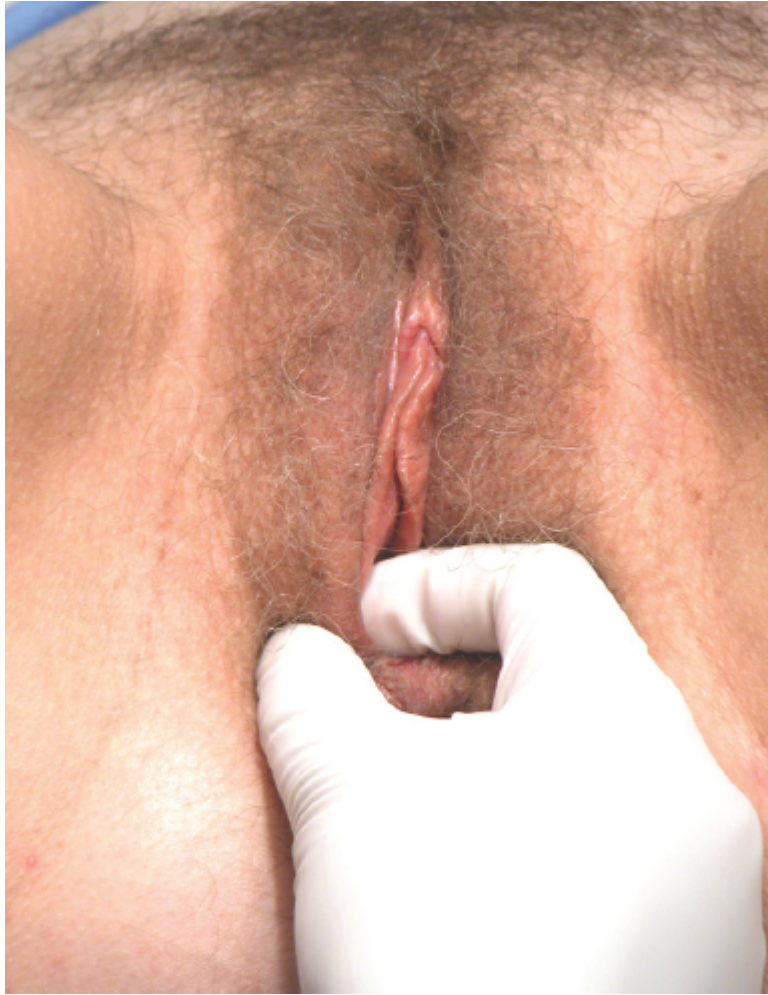

FIGURE 21-8. Palpating the Bartholin gland.

A Bartholin gland may become acutely or chronically infected, resulting in swelling. See [Table 21-2](#), [Bulges and Swelling of the Vulva, Vagina, and Urethra](#), p. 720.

Internal Examination

Insert the Speculum.

Select a speculum of appropriate size and shape, and moisten it with warm water. (Lubricants or gels may interfere with cytologic studies and bacterial or viral cultures so use it sparingly.) *Let the patient know you are about to insert the speculum and will be applying downward pressure.*

Gently separate the labia minora and introduce the closed speculum at approximately 30° downward toward the cervix (Fig. 21-9). Some clinicians carefully enlarge the vaginal introitus by lubricating one finger with water and applying downward pressure at its lower margin, then palpate the location of the cervix in order to angle the speculum more accurately.

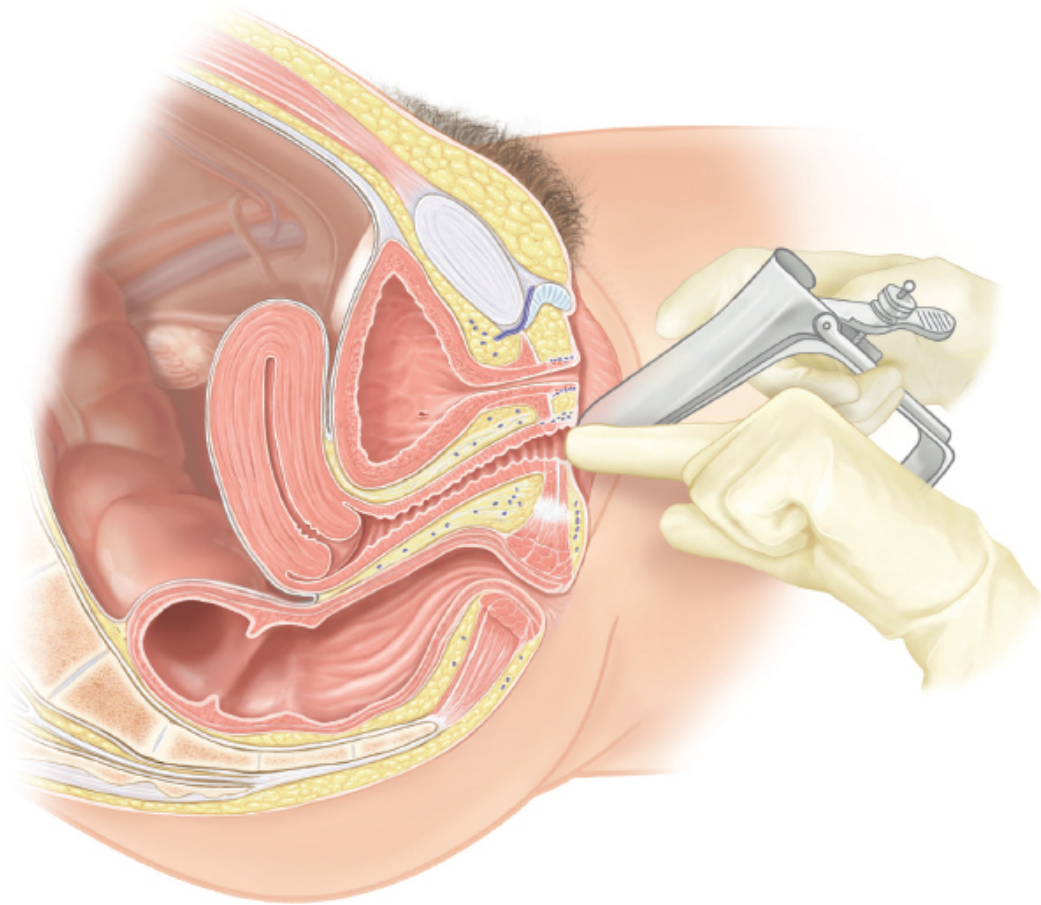

FIGURE 21-9. Gently inserting the vaginal speculum.

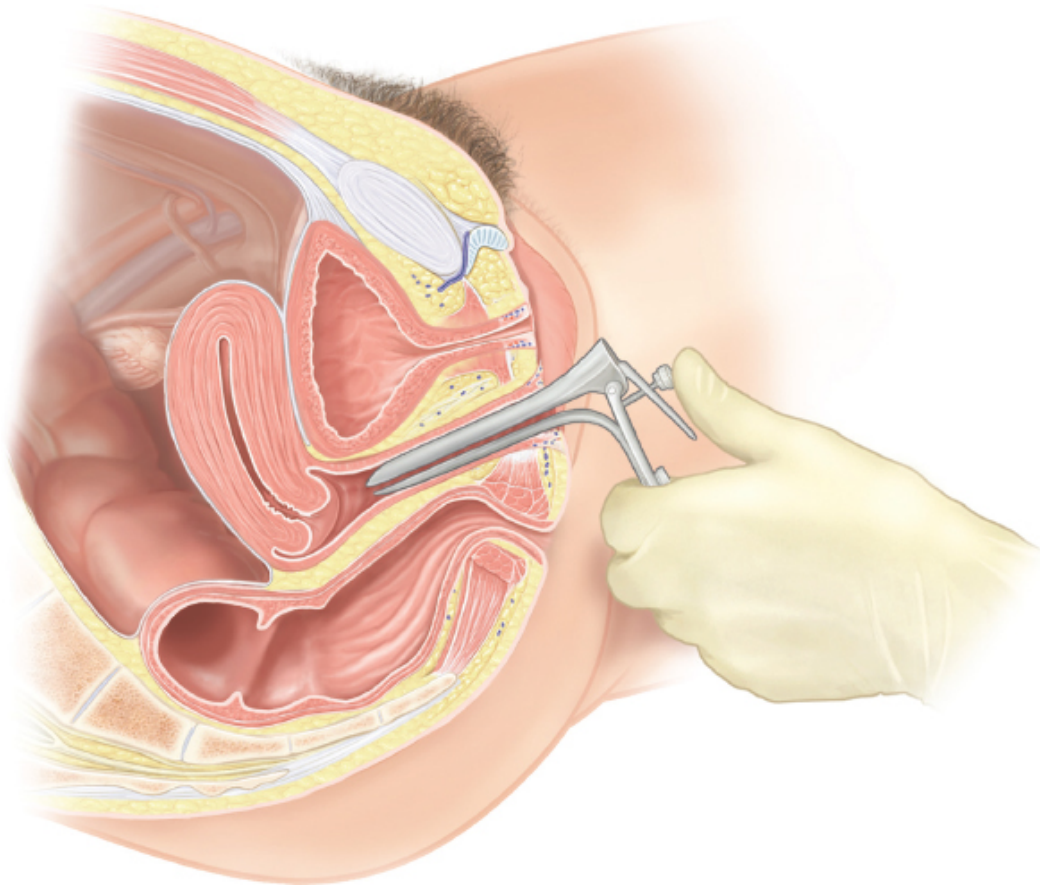

FIGURE 21-10. Inserting the speculum to its full length.

See [Table 21-4](#), [Variations in the Cervical Surface](#), p. 722; [Table 21-5](#), [Shapes of the Cervical Os](#), p. 723; and [Table 21-6](#), [Abnormalities of the Cervix](#), p. 723.

Inspect the Cervix.

After placing the speculum in the vagina, remove your fingers of your other hand from the introitus. Rotate the speculum into a horizontal position, maintaining pressure posteriorly, and insert it to its full length ([Fig. 21-10](#)). Then slowly open the speculum to visualize the cervix. Do not open the blades of the speculum prematurely. Rotate and adjust the speculum until it cups the cervix and brings it into full view ([Fig. 21-11](#)). Fix the speculum in its open position by tightening the thumbscrew. Position the light until you can see the cervix well. When the uterus is retroverted, the cervix points more anteriorly than illustrated. If you have difficulty finding the cervix,

withdraw the speculum slightly and reposition it on a different slope. If a discharge obscures your view, wipe it away gently with a large cotton swab.

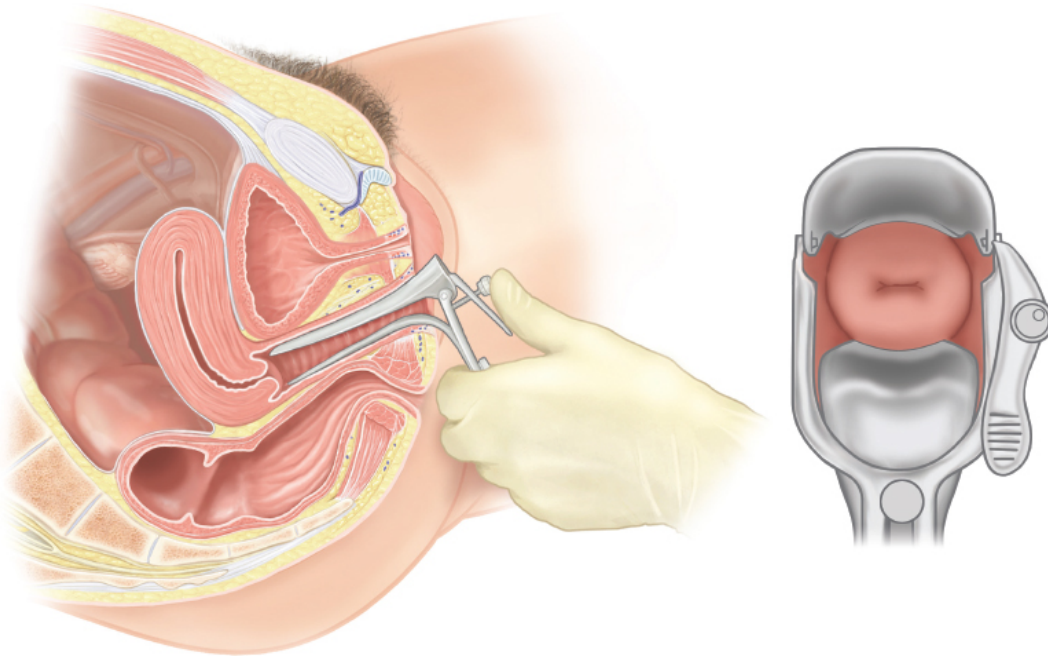

FIGURE 21-11. Visualizing the cervix.

A yellowish discharge on the endocervical swab commonly represents mucopurulent cervicitis from *Chlamydia trachomatis*, *Neisseria gonorrhoeae*, or *herpes simplex* (p. 716). Raised, friable, or lobed wart-like lesions are seen with condylomata or cervical cancer.

Note the color of the cervix; its position and surface characteristics; and any ulcerations, nodules, masses, bleeding, or discharge. Inspect the cervical os for discharge.

Look for lateral displacement of the cervix in endometriosis involving the uterosacral ligaments.

Inspect the Vagina.

Withdraw the speculum slowly while observing the vaginal walls. As the speculum clears the cervix, release the thumbscrew and maintain the open position of the speculum with your thumb. Inspect the vaginal walls for masses, lesions, or abnormal discharge or bleeding. Check for bulging in the

vaginal wall. Remove either the upper or lower blade of the speculum (or use a single-blade speculum) and ask the woman to bear down so that you can assess the location of vaginal wall relaxation or the degree of uterine prolapse.

See Table 21-3, Vaginal Discharge, p. 721.

Vaginal discharge often accompanies infection from *Candida*, *Trichomonas vaginalis*, and bacterial vaginosis. Diagnosis depends on laboratory tests because the sensitivity and specificity of discharge characteristics are low.^{16,17} Vaginal cancer is rare; diethylstilbestrol (DES) exposure in utero and HPV infection are risk factors.

Use of the cervical broom and liquid-based cytology is increasingly common and can also be used to test for chlamydia and gonorrhea.

After inspection is completed, the speculum is gently closed and removed.

Use of the lower blade as a retractor during bearing down helps expose anterior vaginal wall defects such as cystoceles; likewise, use of the upper blade helps expose rectoceles. See Table 21-2, Bulges and Swelling of the Vulva, Vagina, and Urethra, p. 720.

Obtain Specimens for Cervical Cytology (Pap Smears)

Cervical Cytology. Obtain one specimen from the endocervix and another from the ectocervix, or a combination specimen using the cervical brush (“broom”); see Box 21-4. For best results, the patient should not be menstruating. She should avoid intercourse and use of douches, tampons, contraceptive foams or creams, and vaginal suppositories for 48 hours before the examination. For sexually active women age 26 years or younger, and for other asymptomatic women at increased risk of infection, plan to culture the cervix routinely for *Chlamydia*.¹⁸

Box 21-4. Obtaining the Pap Smear: Options for Specimen Collection

Cervical Broom

Many clinicians use a plastic brush tipped with a broom-like fringe to collect a single specimen containing both squamous and columnar epithelial cells. Rotate the tip of the brush in the cervical os, in a full clockwise direction, then place the sample directly into preservative so that the laboratory can prepare the slide (liquid-based cytology).

Alternatively, stroke each side of the brush on the glass slide. Promptly place the slide in solution or spray with a fixative as described on the next page.



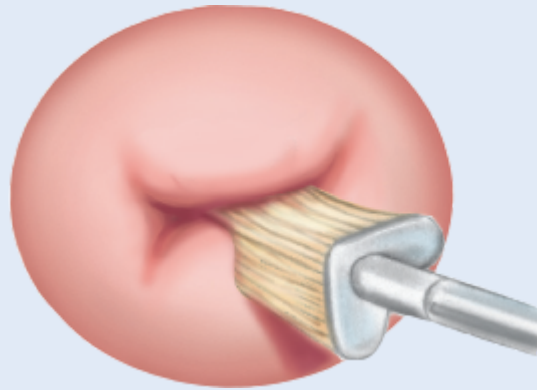

Cervical Scrape

Place the longer end of the scraper in the cervical os. Press, turn, and scrape in a full circle, making sure to include the *transformation zone* and the *squamocolumnar junction*. Smear the specimen on a glass slide. Set the slide in a safe spot that is easy to reach. Note that doing the cervical scrape first reduces the presence of red blood cells, which sometimes appear after rotating the endocervical brush.



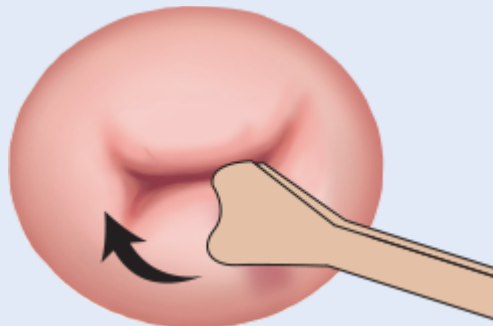

Endocervical Brush

Place the endocervical brush in the cervical os. Roll it between your thumb and index finger, clockwise and counterclockwise. Remove the brush and smear the glass slide using a gentle painting motion to avoid destroying any cells. Place the slide into an ether–alcohol solution at once, or spray it promptly with a special fixative.

Note that for pregnant women, a cotton-tipped applicator, moistened with saline, is advised in place of the endocervical brush.



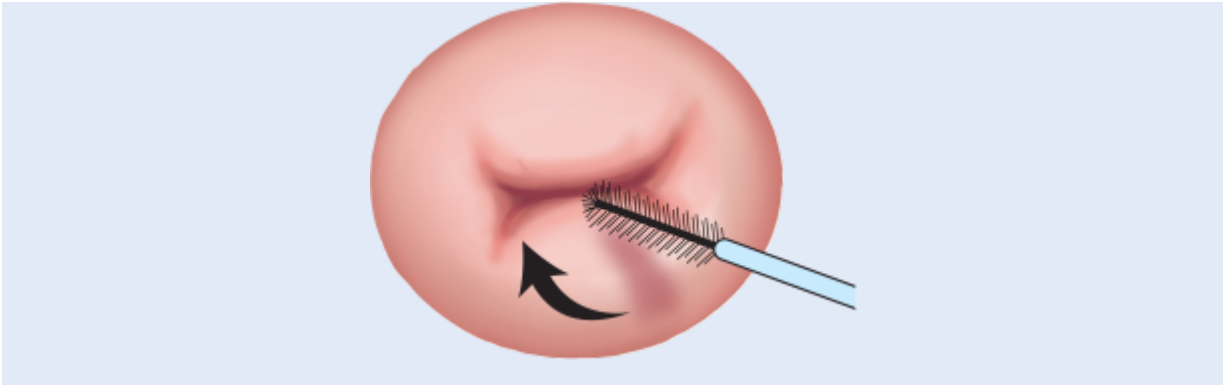

Perform a Bimanual Examination.

Lubricate the index and middle fingers of one of your gloved hands, and, *from a standing position, insert your lubricated fingers into the vagina*, again exerting pressure primarily posteriorly. Your thumb should be abducted, your third and fourth fingers flexed into your palm (Fig. 21-12). Pressing inward on the perineum with your flexed fingers causes little, if any, discomfort and allows you to position your palpating fingers correctly. Note any lesions or tenderness in the vaginal wall, including the region of the urethra and the bladder anteriorly.

Stool in the rectum may simulate a rectovaginal mass, but, unlike a malignant mass, it can usually be dented by digital pressure. Rectovaginal examination confirms the distinction.

- *Palpate the cervix*, noting its position, shape, consistency, regularity, mobility, and tenderness. Normally, the cervix can be moved somewhat without pain. Feel the fornices around the cervix and note any nodularity, immobility, and tenderness in this area.

Cervical motion tenderness and/or adnexal tenderness are hallmarks of PID, ectopic pregnancy, and appendicitis.

Nodularity, immobility, and tenderness in the fornices may result from endometriosis.

- *Palpate the uterus*. Place your other hand on the lower abdomen just above the symphysis pubis. While you elevate the cervix and uterus with your pelvic hand, press your abdominal hand in and down, trying to grasp the uterus between your two hands (see Fig. 21-12). Note its size, shape, consistency, and mobility, and identify any tenderness or masses.

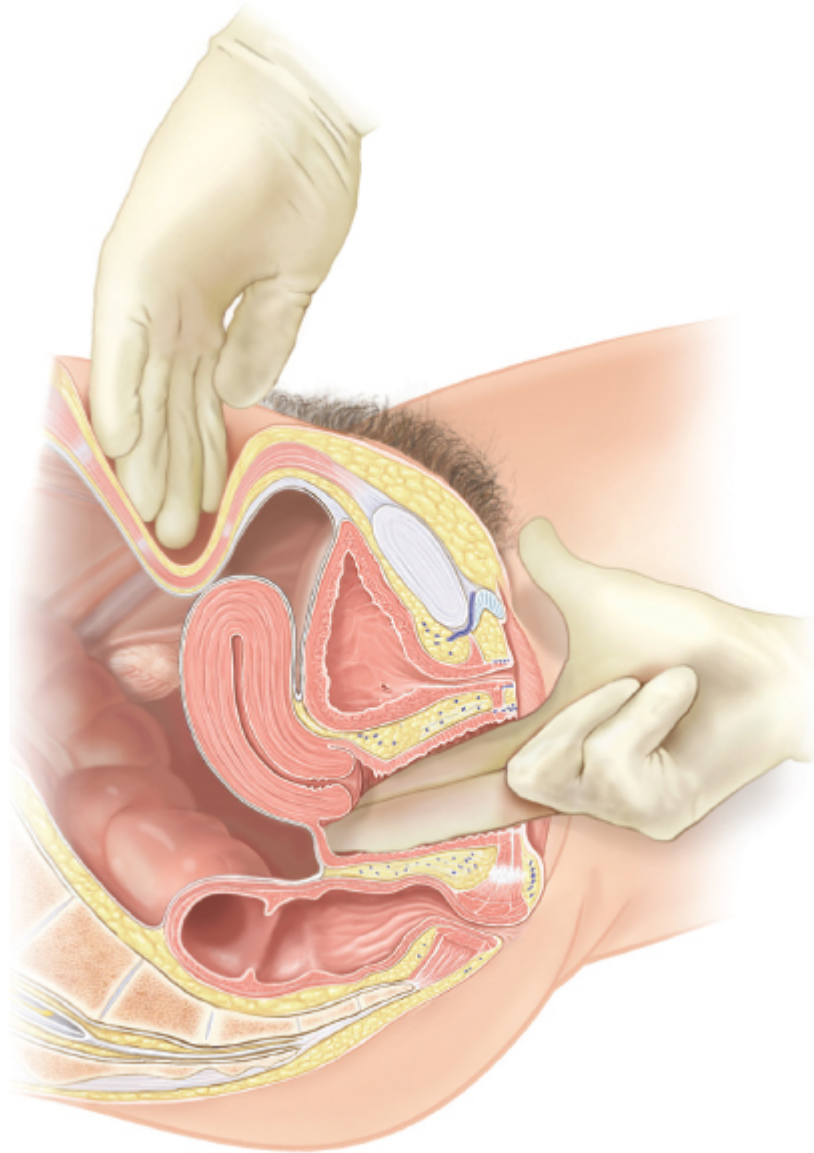

FIGURE 21-12. Performing a bimanual examination.

See [Table 21-7](#), Positions of the Uterus, p. 724, and [Table 21-8](#), Abnormalities of the Uterus, p. 725.

Uterine enlargement suggests pregnancy, uterine myomas (fibroids), or malignancy.

Nodules on the uterine surfaces suggest myomas (see p. 725).

If you cannot feel the uterus with either of these maneuvers, it may be tipped posteriorly. Slide your pelvic fingers into the posterior fornix and

feel for the uterus butting against your fingertips. An obese or poorly relaxed abdominal wall may also prevent you from feeling the uterus even when it is located anteriorly.

See retroversion and retroflexion of the uterus (p. 724).

- *Palpate each ovary.* Place your abdominal hand on the right lower quadrant, and your pelvic hand in the right lateral fornix (Fig. 21-13). Press your abdominal hand in and down, trying to push the adnexal structures toward your pelvic hand. Try to identify the right ovary or any adjacent adnexal masses. By moving your hands slightly, slide the adnexal structures between your fingers, if possible, and note their size, shape, consistency, mobility, and tenderness. Repeat the procedure on the left side.

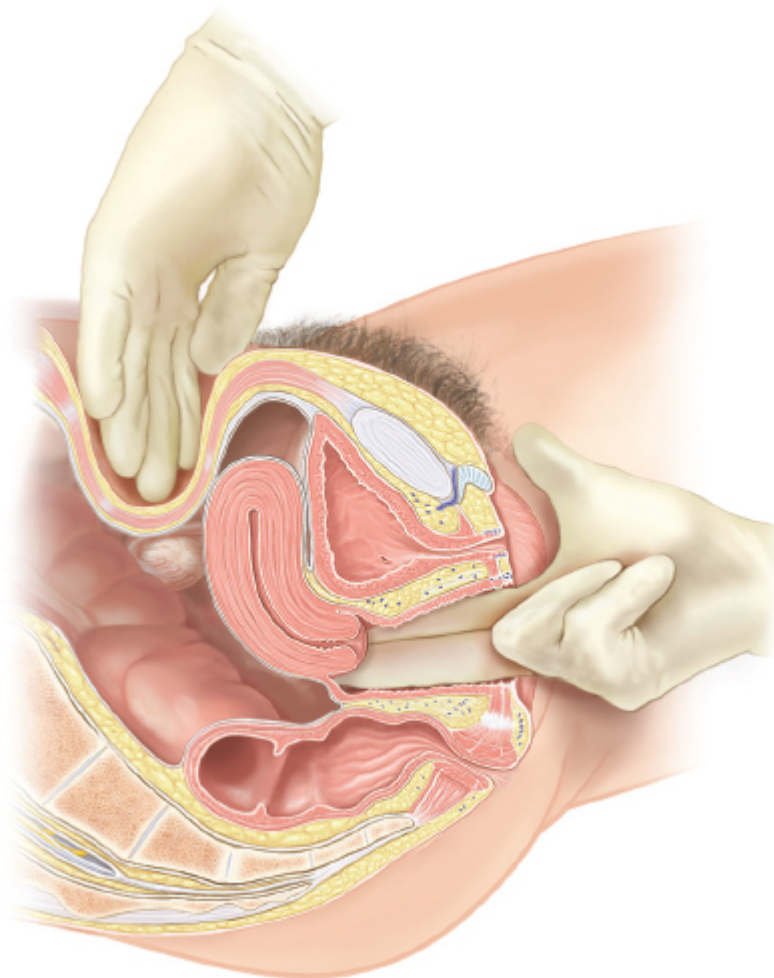

FIGURE 21-13. Palpating the ovaries.

Within 3 to 5 years after menopause, the ovaries become atrophic and usually nonpalpable. In postmenopausal women, investigate a palpable ovary for possible ovarian cyst or ovarian cancer. Pelvic pain, bloating, increased abdominal size, and urinary tract symptoms are more common in women with ovarian cancer.¹⁹

Normal ovaries are somewhat tender. They are usually palpable in slender relaxed women, but are difficult or impossible to feel in women who are obese or tense.

Adnexal masses can also arise from a tubo-ovarian abscess; salpingitis, or inflammation of the fallopian tubes from PID; or ectopic pregnancy. Distinguish such a mass from a uterine myoma. See Table 21-9, Adnexal Masses, p. 726.

Assess the Pelvic Floor Muscles for Strength and Tenderness.

Ask the patient to squeeze around your fingers as long and as hard as she can. Snug compression of your fingers that lasts 3 or more seconds is full strength. Then, with your fingers still placed against the vaginal walls inferiorly, ask the patient to cough several times or to bear down (*Valsalva maneuver*). Look for any urinary leakage during increased abdominal pressure. Watch for abdominal muscle over-recruitment or tightening of the adductor or gluteal muscles.

Muscle weakness arises from aging, vaginal deliveries, and neurologic conditions and contributes to the urine leakage of stress incontinence during increased abdominal pressure. Overrecruitment with tightening, vaginal wall tenderness, and referred pain signal pelvic pain from pelvic floor spasm, interstitial cystitis, vulvodynia, and urethral spasm.

In patients with pelvic pain or vaginal wall tenderness, palpate the external pelvic floor muscles in a clockwise rotation to identify trigger points.

Trigger point tenderness in these muscles accompanies pelvic floor spasm and pelvic floor dysfunction from trauma, interstitial cystitis, and fibromyalgia. Pelvic floor disorders, present in ~25%

of all women and $\geq 30\%$ of older women, include urinary and fecal incontinence, pelvic organ prolapse, and other sensory and emptying abnormalities of the lower urinary and GI tracts.²

Perform a Rectovaginal Examination, if Indicated.

The rectovaginal examination (Fig. 21-14) has the following primary purposes: to palpate a retroverted uterus, the uterosacral ligaments, cul-de-sac, and adnexa; and to assess pelvic pathology.

Nodularity and thickening of the uterosacral ligaments occur in endometriosis, also pain with uterine movement.

After withdrawing your fingers from the bimanual examination, change your gloves and lubricate your fingers as needed. Slowly reintroduce your index finger into the vagina and your middle finger into the rectum. Ask the patient to strain down as you do this to relax her anal sphincter. Mention that this may stimulate an urge to move her bowels, but this will not occur. Apply pressure against the anterior and lateral walls with the examining fingers, and downward pressure with the hand on the abdomen.

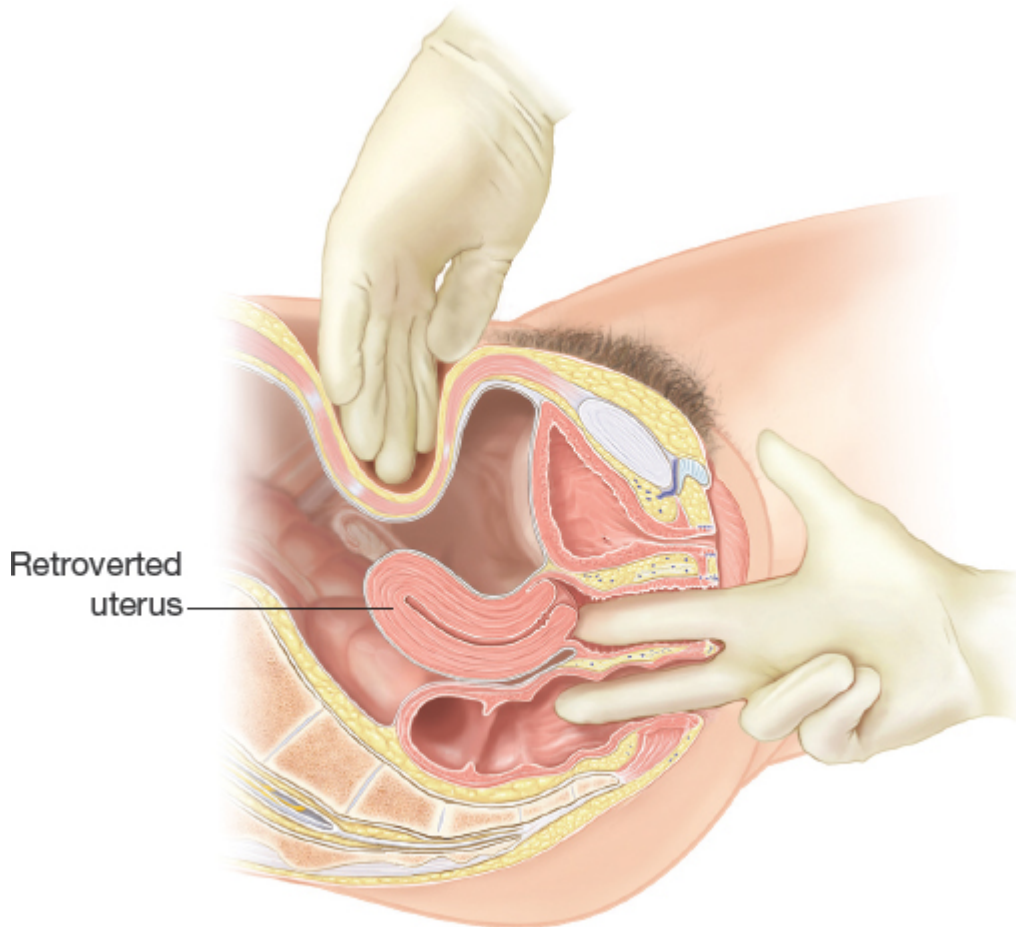

FIGURE 21-14. Examining the rectovaginal area.

Check the *rectal vault* for masses. If fecal blood testing is planned, change gloves to avoid contaminating fecal material with any blood provoked by collecting the Pap smear. After the examination, wipe off the external genitalia and rectum, or offer several pieces of soft, absorbent disposable paper to the patient so that she can do it herself.

See Chapter 22, Anus, Rectum, and Prostate, pp. 711–713.

Hernias

Hernias of the groin occur in women as well as men, but they are much less common. The examination techniques are basically the same as for men (see pp. 685–688). A woman should also stand up to be examined. To feel an indirect inguinal hernia, however, palpate in the labia majora and upward to just lateral to the pubic tubercles.

Indirect inguinal hernias are the most common type of hernias in women. Femoral hernias rank second.

SPECIAL TECHNIQUES

Assessing Urethritis

To evaluate possible urethritis or inflammation of the paraurethral glands, insert your index finger into the vagina and milk the urethra gently outward from the inside (Fig. 21-15). Note any discharge from or about the urethral meatus. If present, culture it.



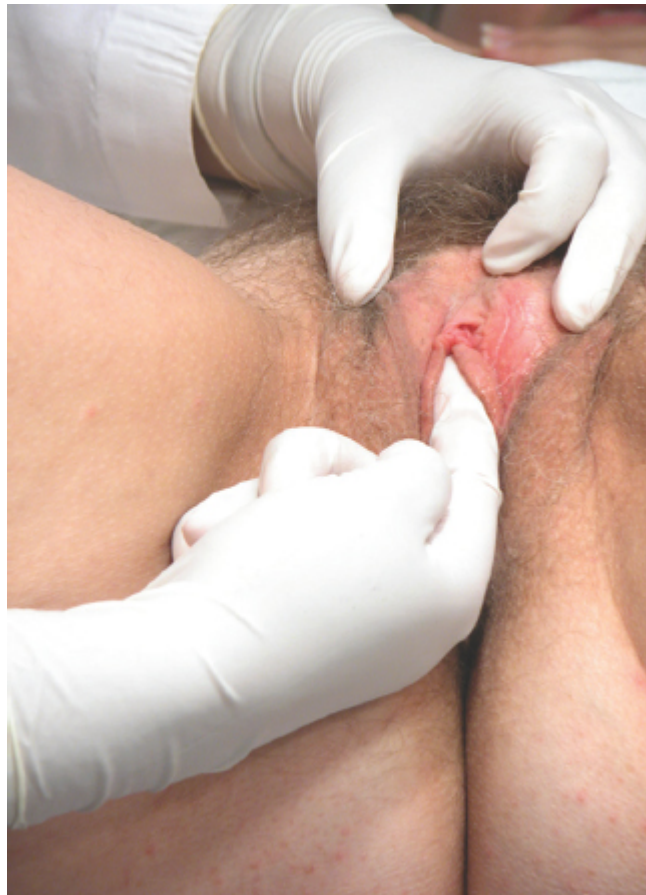

FIGURE 21-15. Milking the urethra.

Causes of urethritis include infection from *C. trachomatis* and *N. gonorrhoeae*.

RECORDING YOUR FINDINGS

Note that initially you may use sentences to describe your findings; later you will use phrases.

Recording the Female Genitalia Examination

“No inguinal adenopathy. External genitalia without erythema, lesions, or masses. Vaginal mucosa pink. Cervix parous, pink, and without discharge. Uterus anterior, midline, smooth, and not enlarged. No adnexal tenderness. Pap smear obtained. Rectovaginal wall intact. Rectal vault without masses. Stool brown and negative for fecal blood.”

OR

“Bilateral shotty inguinal adenopathy. External genitalia without erythema or lesions. Vaginal mucosa and cervix coated with thin white homogeneous discharge with mild fishy odor. After swabbing cervix, no discharge visible in the cervical os. Uterus midline; no adnexal masses. Rectal vault without masses. Stool brown and negative for fecal blood. pH of vaginal discharge >4.5.”

These findings are consistent with bacterial vaginosis.

HEALTH PROMOTION AND COUNSELING: EVIDENCE AND RECOMMENDATIONS

Important Topics for Health Promotion and Counseling

- Cervical cancer
- Menopause and hormone replacement therapy
- Ovarian cancer

Cervical Cancer

Epidemiology.

Worldwide, cervical cancer is the fourth most frequently diagnosed cancer among women and their fourth leading cause of cancer death.²³ However, cancer incidence and mortality are much lower in developed countries. Among American women, cervical cancers are not among either the top 10 most frequently diagnosed cancers or the top 10 leading causes of cancer death.²⁴ The lifetime risk for being diagnosed with cervical cancer in the United States is about 1 in 160, while the lifetime risk for dying from cervical cancer is less than 1 in 400. Human papillomavirus (HPV), particularly types 16 and 18, is found in virtually all cervical cancers. HPV is sexually transmitted, and having multiple sexual partners and an earlier age of sexual activity are risk factors for developing cervical cancer.²⁵ Other important risk factors include inadequate screening with the Papanicolaou (Pap) smear, immunosuppression, long-term use of oral contraception, coinfection with *Chlamydia trachomatis*, previous cervical cancer or high-grade precancerous lesion, tobacco smoking, in utero exposure to diethylstilbestrol (DES), and having more than three full-term pregnancies.

Cervical Cancer Prevention and Screening.

HPV vaccination offers the opportunity to prevent cervical cancer and precancers. The Advisory Committee on Immunization Practices (ACIP) has recommended HPV vaccination for females since 2006 and for males since 2011.²⁶ In the United States, the only currently available HPV vaccine is the 9-valent vaccine, which targets HPV infections that can cause cervical, vulvar, vaginal, anal, and oropharyngeal cancers as well as most anogenital warts.

HPV Vaccine Recommendations. The ACIP recommends routine vaccination for females and males beginning at age 11 or 12 years, though vaccinations can be first given at age 9.²⁷ For persons being vaccinated before age 15, the recommendation is two doses of HPV vaccine within 6 to 12 months. For persons first being vaccinated at ages 15 through 26 and immunocompromised persons ages 9 through 26, the recommendation is for three doses of HPV vaccine (0, 1 to 2, and 6 months). Vaccination is also

recommended for all persons through age 26 who were not previously adequately vaccinated.²⁷ The ACIP also recommends that clinicians consider discussing HPV vaccination for adults age 27 through 45 years who were not adequately vaccinated and who are at risk for acquiring new HPV infections. Vaccinated women should still get cervical cancer screening (see [Box 21-5](#)) and recognize that using condoms does not eliminate the risk of cervical HPV infection.

Screening.

Widespread organized cervical screening with the Pap smear has contributed to significant declines in cervical cancer incidence and mortality since the 1960s. Pap smears can identify high-risk precancerous changes or early cancers that can be further evaluated and treated by gynecologists.²⁸ In 2018, the U.S. Preventive Services Task Force (USPSTF) reissued guidelines on cervical cancer screening for average-risk women([Box 21-5](#)).²⁹ The guidelines defined average risk as having no history of a high-grade, precancerous cervical lesion or cervical cancer; not being immunocompromised; and having no in utero exposure to DES. The USPSTF gave a grade A recommendation for screening women ages 21 to 65 years. Women ages 21 to 29 years should be screened every 3 years with cytology alone. Women ages 30 to 65 years can be screened every 3 years with cytology alone, every 5 years with HPV testing for high-risk types alone, or every 5 years with both tests together. They recommended against screening women younger than age 21, average-risk women older than 65 with adequate previous screening, and women who had undergone hysterectomy with removal of the cervix (grade D). A multidisciplinary expert panel suggested that primary high-risk HPV testing alone can be used starting at age 25.³⁰ The American College of Physicians found no evidence supporting screening with routine pelvic examinations alone in average-risk, asymptomatic adult women (as distinct from cervical cancer screening or symptom-based examination).³¹

Box 21-5. Current Cervical Cancer Screening Guidelines for Average-Risk Women: USPSTF, ACS/ASCCP/ASCP, and ACOG ^{29,30,32}	
Variables	Recommendation

Age at which to begin screening	21 yrs
Screening method and interval	Ages 21–65 yrs: cytology every 3 yrs OR Ages 21–29 yrs: cytology every 3 yrs Ages 30–65 yrs: cytology plus HPV testing (for high-risk or oncogenic HPV types) every 5 yrs; HPV testing alone (age 25 or 30)
Age at which to end screening	Age >65 yrs, assuming three consecutive negative results on cytology or two consecutive negative results on cytology plus HPV testing within 10 yrs before cessation of screening, with the most recent test performed within 5 yrs
Screening after hysterectomy with removal of the cervix	Not recommended

Menopause and Hormone Replacement Therapy

Menopause may bring psychological and physiologic changes ranging from mood shifts to hot flashes to vaginal drying and bone loss. For many years, hormone replacement therapy (HRT) with oral estrogen \pm progestin was recommended to treat menopausal symptoms and protect against bone loss and cardiovascular disease events. However, the Women's Health Initiative, a large randomized, controlled trial investigating the use of postmenopausal HRT found that receiving hormones increased risks for cardiovascular disease events and breast cancer.³³ The USPSTF recommends against the use of either estrogen alone (for women who have had a hysterectomy) or combined use of estrogen and progestin for preventing chronic conditions in postmenopausal women (D recommendations).³⁴ However, the USPSTF recommendation did not address using HRT to treat menopausal symptoms. The American College of Obstetricians and Gynecologists (ACOG) advises individualized decision making regarding using HRT for menopausal symptoms based on a woman's symptom severity and risk–benefit ratio.³⁵ Doses should be low, prescribed early in menopause, and for the shortest acceptable duration.

Ovarian Cancer

Ovarian cancer was expected to be diagnosed in over 22,000 U.S. women in 2019 and to cause nearly 14,000 deaths.³⁶ Ovarian cancer is the fifth leading cause of cancer death among U.S. women. Ovarian cancer is associated with

hereditary cancer syndromes such as mutations in the *BRCA1* or *BRCA2* genes, which increase risks for breast and ovarian cancers.³⁷ Women with worrisome family histories should be referred to a genetic counselor. Women found to have a *BRCA* mutation might be advised to screen for ovarian cancer with transvaginal ultrasound, pelvic examination, or serum cancer antigen 125 testing. However, none of these screening methods have been proven effective in reducing ovarian cancer mortality. Chemoprevention or prophylactic surgery, though, might reduce ovarian cancer risk in women with a *BRCA* mutation. Meanwhile, the USPSTF recommends against any ovarian cancer screening among asymptomatic, average-risk women (grade D).³⁸

Table 21-1. Lesions of the Vulva



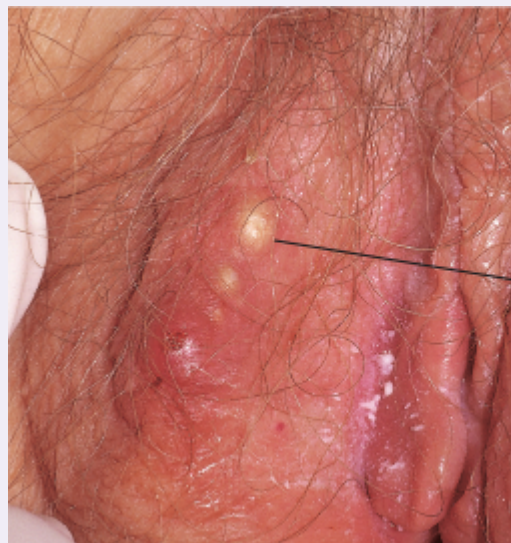

Cystic
nodule
in skin

Epidermoid Cyst

A small firm round cystic nodule in the labia suggests an epidermoid cyst. These are yellowish in color. Look for the dark punctum marking the blocked opening of the gland.



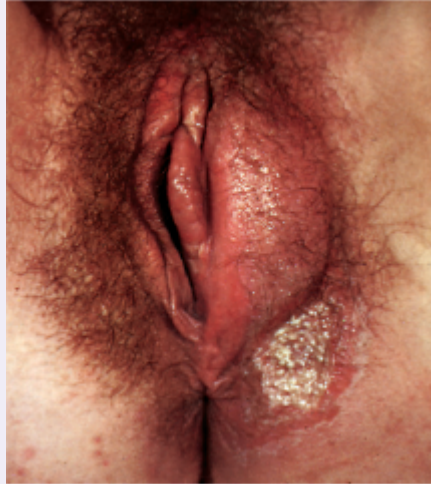

Syphilitic Chancre

This firm painless ulcer from primary syphilis forms ~21 d after exposure to *Treponema pallidum*. It may remain hidden and undetected in the vagina and heals regardless of treatment in 3–6 wks.

Shallow
ulcers on
red bases



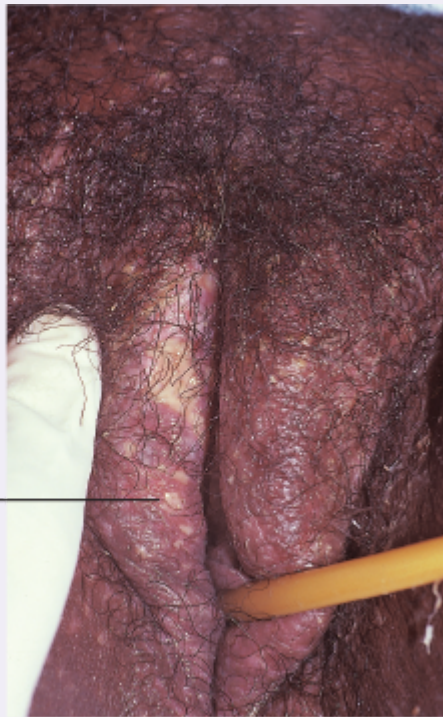

Genital Herpes

Shallow small painful ulcers on red bases are suspicious for infection from genital herpes simplex virus 1 or 2. Ulcers may take 2–4 wks to heal. Recurrent outbreaks of localized vesicles, then ulcers are common.



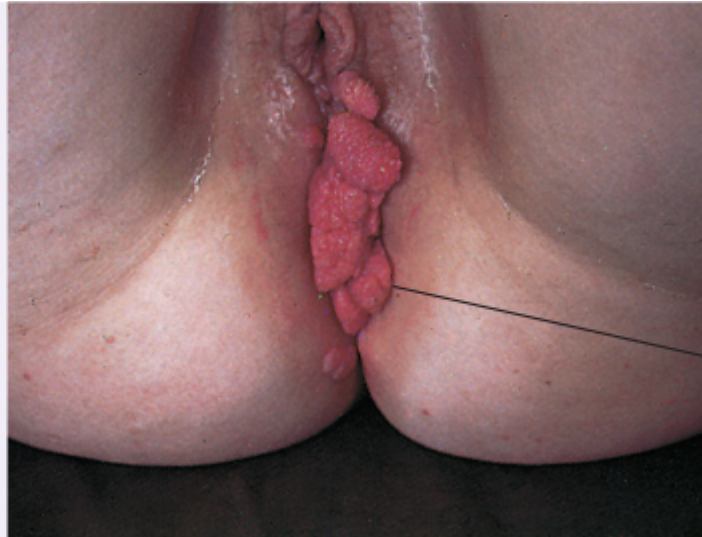

Warts

Venereal Wart (*Condyloma Acuminatum*)

Warty lesions on the labia and within the vestibule are often condyloma acuminata from infection with *human papillomavirus*.



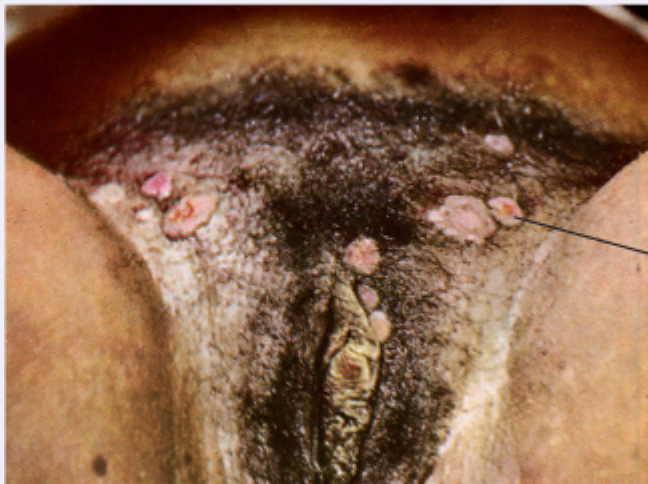

Flat,
gray
papules

Secondary Syphilis (*Condyloma Latum*)

Large raised, round or oval, flat-topped gray or white lesions point to condylomata lata. These are contagious and, along with rash and mucous membrane sores in the mouth, vagina, or anus, are manifestations of secondary syphilis.



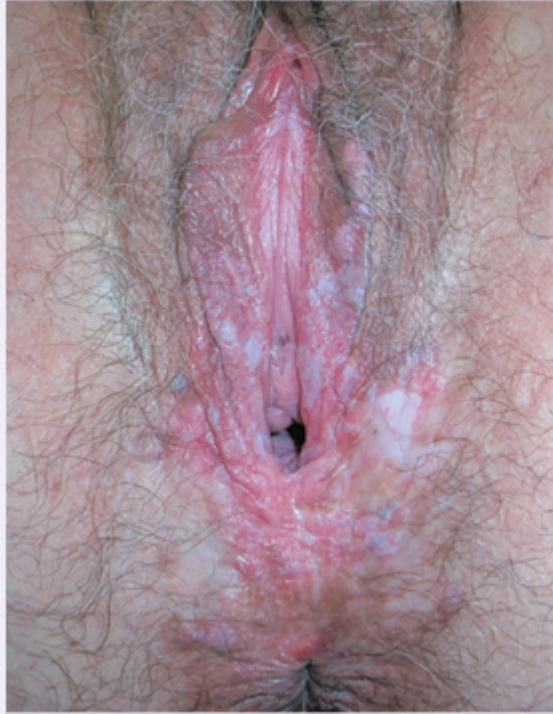

Carcinoma of the Vulva

An ulcerated or raised red vulvar lesion in an elderly woman may be a vulvar carcinoma, usually a squamous cell carcinoma arising on the labia.

Table 21-2. Bulges and Swelling of the Vulva, Vagina, and Urethra



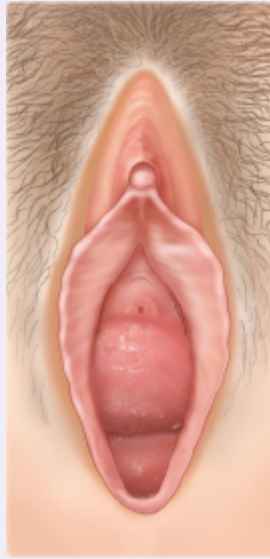

Cystocele

A cystocele is a bulge of the upper two-thirds of the anterior vaginal wall, together with the bladder above it. It results from weakened anterior supporting tissues.



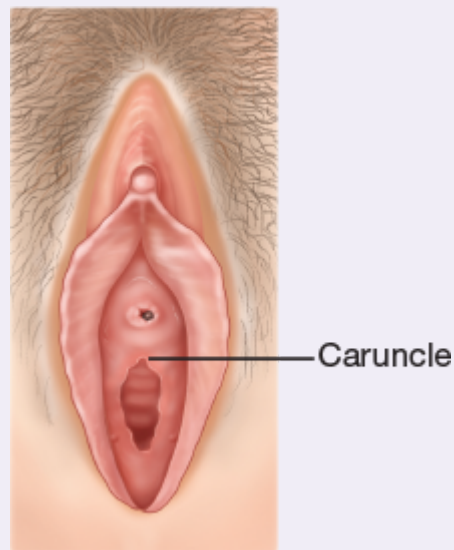

Urethral Caruncle

A urethral caruncle is a small red benign tumor visible at the posterior urethral meatus. It occurs chiefly in postmenopausal women and usually causes no symptoms. Occasionally, a carcinoma of the urethra is mistaken for a caruncle. To check, palpate the urethra through the vagina for thickening, nodularity, or tenderness, and palpate for inguinal lymphadenopathy.



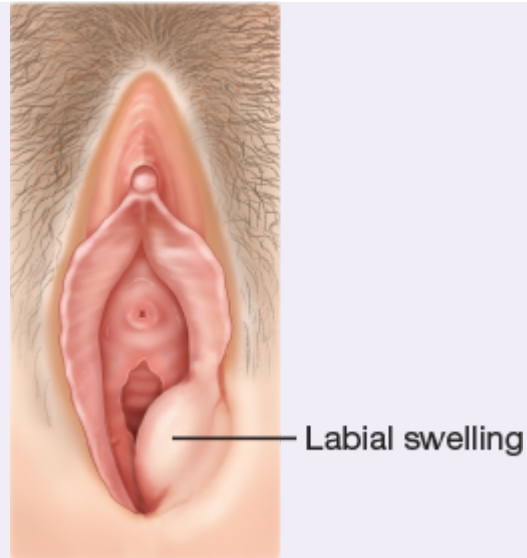

Bartholin Gland Infection

Causes of a Bartholin gland infection include trauma, gonococci, anaerobes like bacteroides and peptostreptococci, and *C. trachomatis*. Acutely, the gland appears as a tense, hot, very tender abscess. Look for pus emerging from the duct or erythema around the duct opening. Chronically, a nontender cyst is felt that may be large or small.



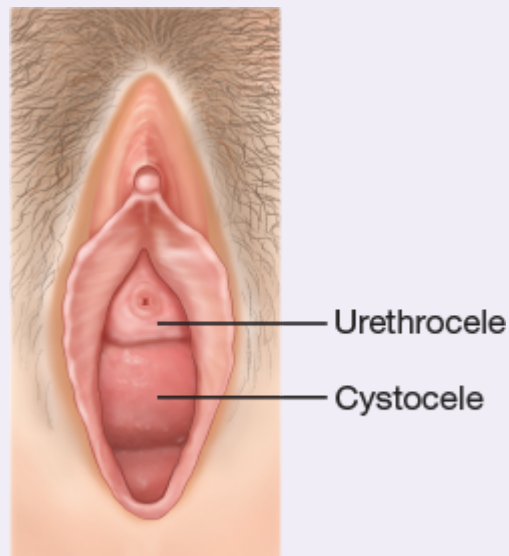

Cystourethrocele

When the entire anterior vaginal wall, together with the bladder and urethra, produces the bulge, a cystourethrocele is present. A groove sometimes defines the border between the urethrocele and cystocele, but is not always present.



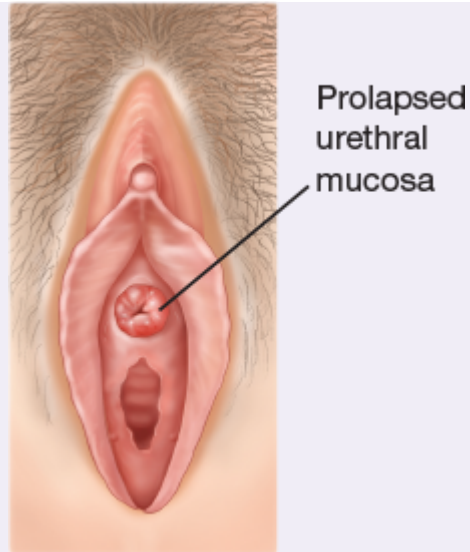

Prolapse of the Urethral Mucosa

Prolapsed urethral mucosa forms a swollen red ring around the urethral meatus. It usually occurs before menarche or after menopause. Identify the urethral meatus at the center of the swelling to make this diagnosis.

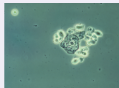
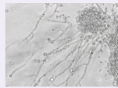
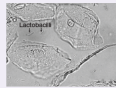


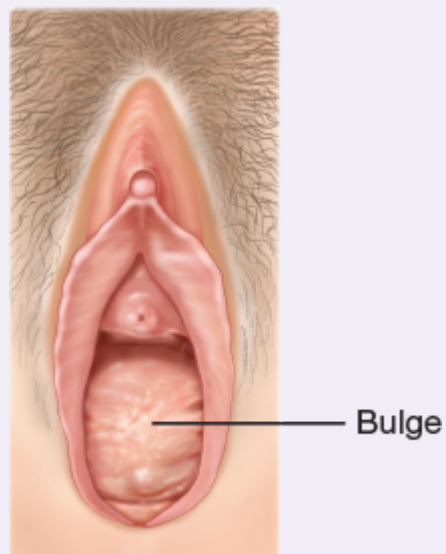

Rectocele

A rectocele is a herniation of the rectum into the posterior wall of the vagina, resulting from a weakness or defect in the endopelvic fascia.

Table 21-3. Vaginal Discharge

Discharge from a vaginal infection must be distinguished from a physiologic discharge. A physiologic discharge is clear or white, may contain white clumps of epithelial cells, and is not malodorous. To distinguish vaginal from cervical discharges, use a large cotton swab to wipe off the cervix. If no cervical discharge is present in the os, suspect a vaginal origin and consider the causes below. Note that the diagnosis of cervicitis or vaginitis hinges on careful collection and analysis of the appropriate laboratory specimens. ^{16,17}

	Trichomonal Vaginitis	Candidal Vaginitis	Bacterial Vaginosis
			
Cause	<i>Trichomonas vaginalis</i> , a protozoan; often but not always acquired sexually	<i>Candida albicans</i> , a yeast (normal overgrowth of vaginal flora); many factors predispose, including antibiotic therapy	Bacterial overgrowth probably from anaerobic bacteria; often transmitted sexually
Discharge	Yellowish green or gray, possibly frothy; often profuse and pooled in the vaginal fornix; may be malodorous	White and curdy; may be thin but typically thick; not as profuse as in trichomonal infection; not malodorous	Gray or white, thin, homogeneous, malodorous; coats the vaginal walls; usually not profuse, may be minimal
Other Symptoms	Pruritus (though not usually as severe as with <i>Candida</i> infection); pain on urination (from skin inflammation or possibly urethritis); dyspareunia	Pruritus; vaginal soreness; pain on urination (from skin inflammation); dyspareunia	Unpleasant fishy or musty genital odor; reported to occur after intercourse
Vulva and Vaginal Mucosa	Vestibule and labia minora may be erythematous; the vaginal mucosa may be diffusely reddened, with small red granular spots or petechiae in the posterior fornix; in mild cases, the	The vulva and even the surrounding skin are often inflamed and sometimes swollen to a variable extent; the vaginal mucosa is often reddened, with white tenacious patches of discharge; the	The vulva and vaginal mucosa usually appear normal

	mucosa looks normal	mucosa may bleed when these patches are scraped off; in mild cases, the mucosa looks normal	
Laboratory Evaluation	Scan saline wet mount for trichomonads	Scan potassium hydroxide (KOH) preparation for the branching hyphae of <i>Candida</i>	Scan saline wet mount for <i>clue cells</i> (epithelial cells with stippled borders); sniff for fishy odor after applying KOH ("whiff test"); test the vaginal secretions for pH >4.5

Table 21-4. Variations in the Cervical Surface

Two kinds of epithelia cover the cervix: (1) shiny pink *squamous epithelium*, which resembles the vaginal epithelium, and (2) deep red, plushy *columnar epithelium*, which is continuous with the endocervical lining. These meet at the *squamocolumnar junction*. When this junction is at or inside the cervical os, only squamous epithelium is seen. A ring of columnar epithelium is often visible to a varying extent around the os—the result of a normal process that accompanies fetal development, menarche, and the first pregnancy.^a



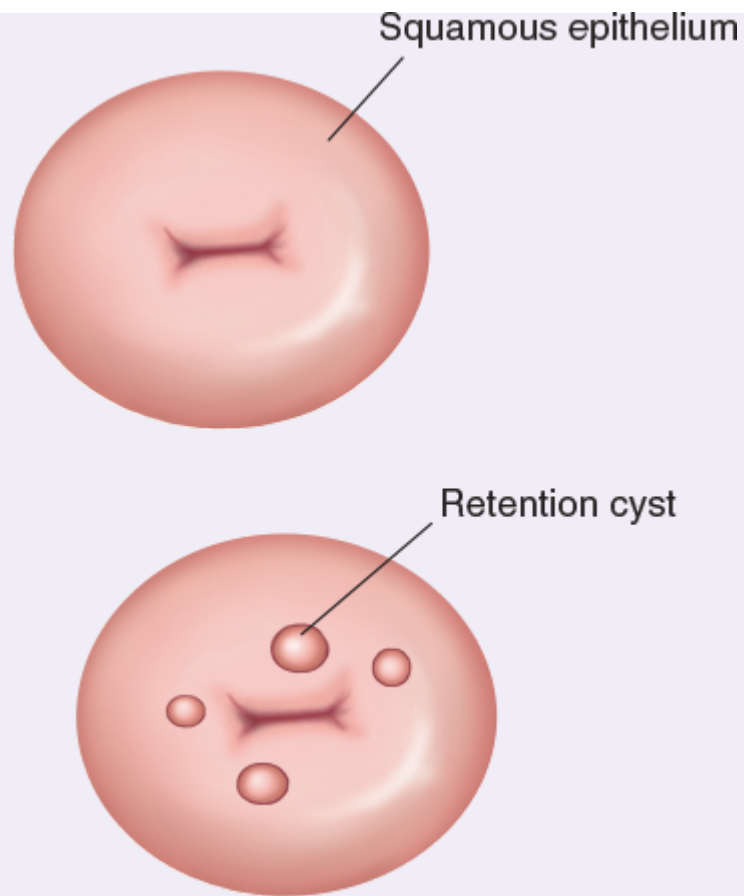

As estrogen stimulation increases during adolescence, all or part of this columnar epithelium is transformed into squamous epithelium by a process termed *metaplasia*. This change may block the secretions of columnar epithelium and cause *retention cysts*, also called *nabothian cysts*. These appear as translucent nodules on the cervical surface and have no pathologic significance.



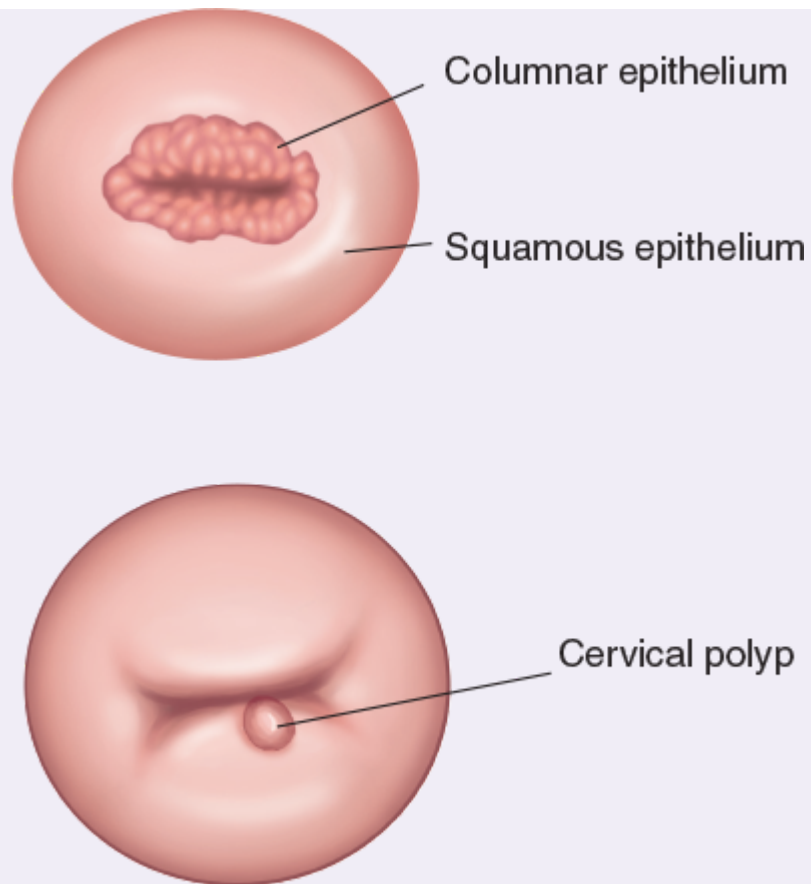

A cervical polyp usually arises from the endocervical canal, becoming visible when it protrudes through the cervical os. It is bright red, soft, and rather fragile. When only the tip is seen, it cannot be differentiated clinically from a polyp originating in the endometrium. Polyps are benign but may bleed.

^aOther terms for the columnar epithelium visible on the ectocervix are *ectropion*, *ectopy*, and *eversion*.

Table 21-5. Shapes of the Cervical Os

Normal

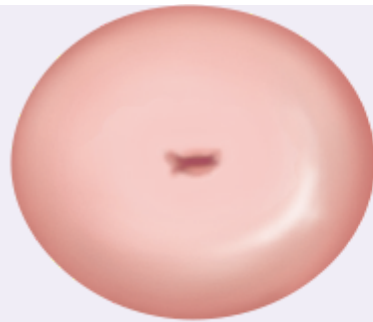

Oval

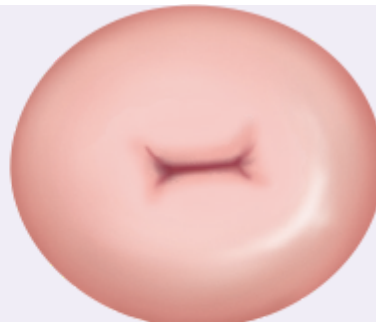

Slit-like

Types of Lacerations from Delivery



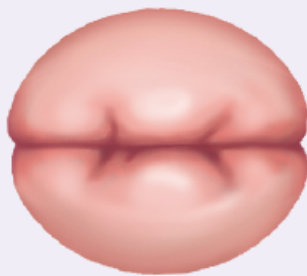

Bilateral transverse

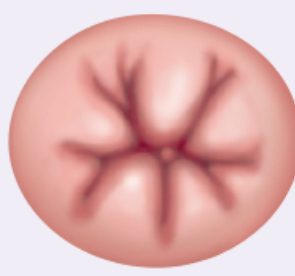

Stellate



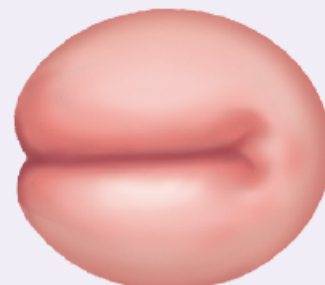

Unilateral transverse

Table 21-6. Abnormalities of the Cervix



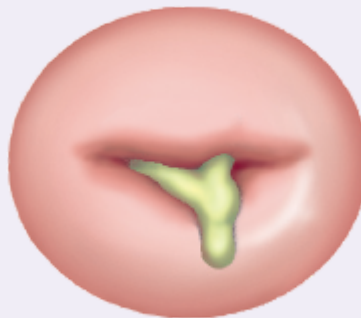

Mucopurulent Cervicitis

Mucopurulent cervicitis produces purulent yellow drainage from the cervical os, usually from *C. trachomatis*, *N. gonorrhoeae*, or herpes infection. These infections are sexually transmitted and may occur without symptoms or signs.



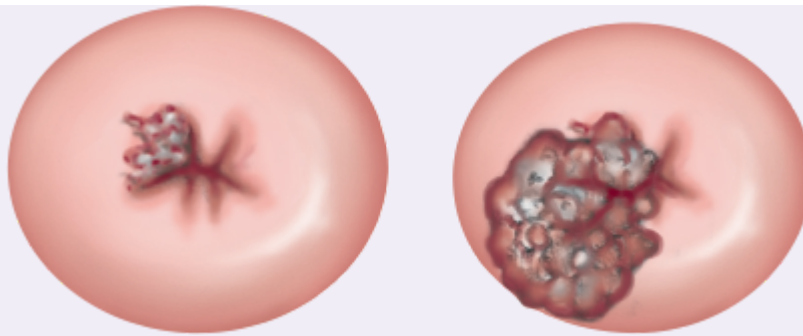

Carcinoma of the Cervix

Carcinoma of the cervix begins in an area of metaplasia. In its earliest stages, it cannot be distinguished from a normal cervix. In later stages, an extensive, irregular, cauliflower-like growth may develop. Early frequent intercourse, multiple partners, smoking, and infection with human papillomavirus increase the risk for cervical cancer.

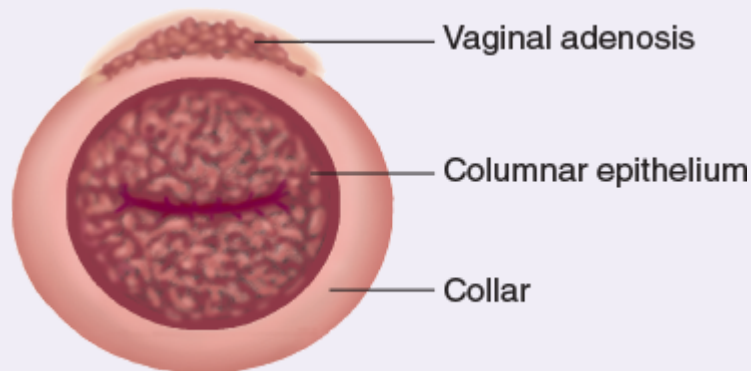

Fetal Exposure to Diethylstilbestrol (DES)

Daughters of women who took DES during pregnancy are at greatly increased risk for several abnormalities, including (1) columnar epithelium that covers most or all of the cervix, (2) vaginal adenosis (i.e., extension of this epithelium to the vaginal wall), and (3) a circular collar or ridge of tissue, of varying shapes, between the cervix and vagina. Much less common is an otherwise rare carcinoma of the upper vagina.

Table 21-7. Positions of the Uterus

Retroversion and retroflexion are usually normal variants.



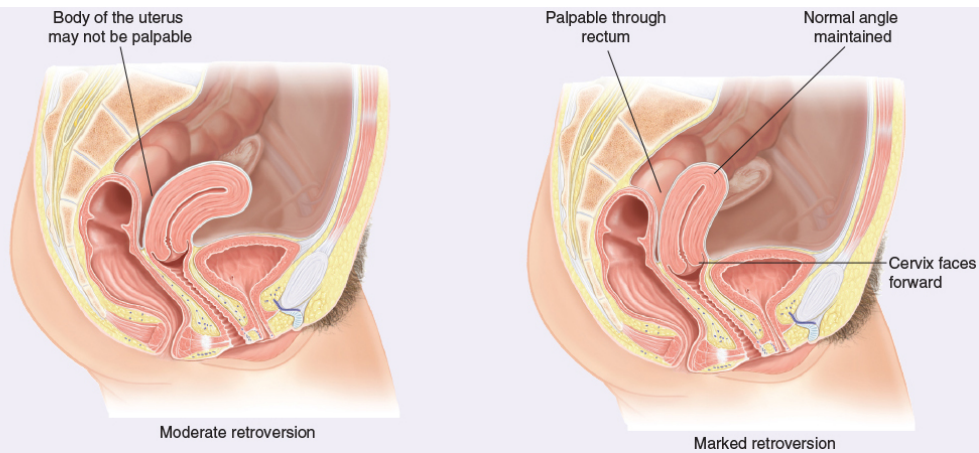

Retroversion of the Uterus

Retroversion of the uterus refers to a tilting backward of the entire uterus, including both the body and the cervix. It is a common variant occurring in approximately 20% of women. Early clues on pelvic examination are a cervix that faces forward and a uterine body that cannot be felt by the abdominal hand. In **moderate retroversion**, the body may not be palpable with either hand. In **marked retroversion**, the body can be felt posteriorly, either through the posterior fornix or through the rectum. A retroverted uterus is usually both mobile and asymptomatic. Occasionally, such a uterus is fixed and immobile, held in place by conditions such as endometriosis or PID.



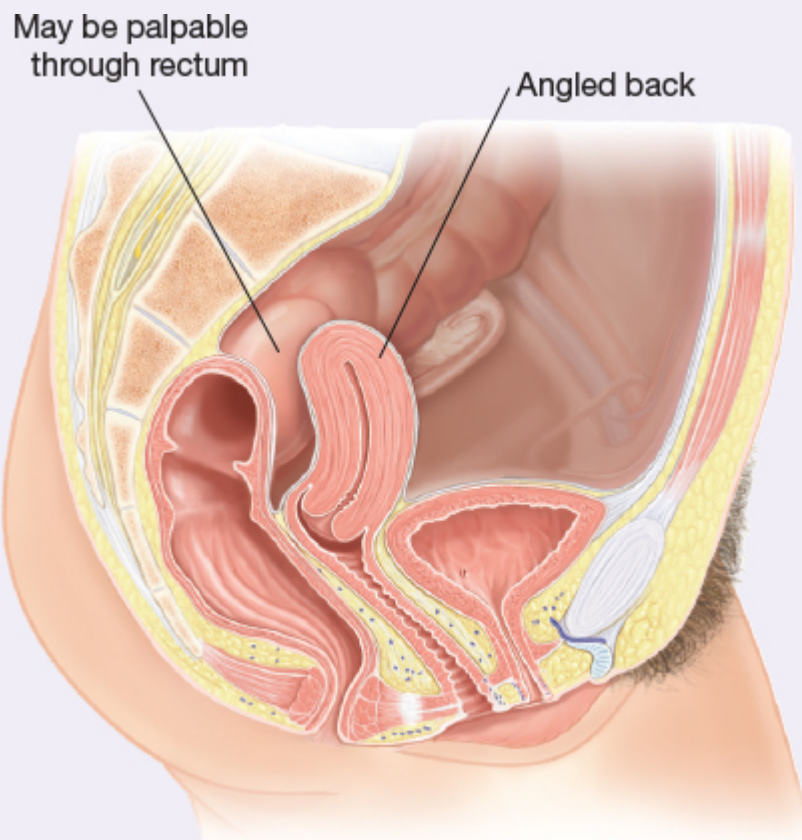

Retroflexion of the Uterus

Retroflexion of the uterus refers to a backward angulation of the body of the uterus in relation to the cervix. The cervix maintains its usual position. The body of the uterus is often palpable through the posterior fornix or through the rectum.

Table 21-8. Abnormalities of the Uterus



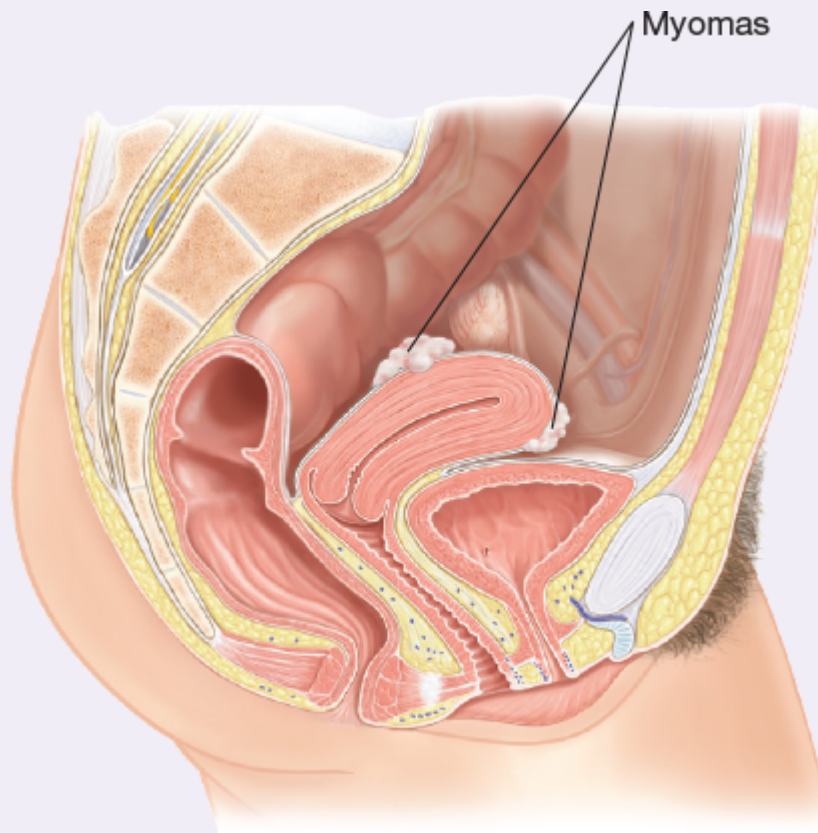

Myomas of the Uterus (Fibroids)

Myomas are very common benign uterine tumors. They may be single or multiple and vary greatly in size, occasionally reaching large proportions. They feel like firm irregular nodules that are continuous with the uterine surface. Occasionally, a myoma projecting laterally is confused with an ovarian mass; a nodule projecting posteriorly can be mistaken for a retroflexed uterus. Submucosal myomas project toward the endometrial cavity and are not palpable, although they may be suspected because of an enlarged uterus.



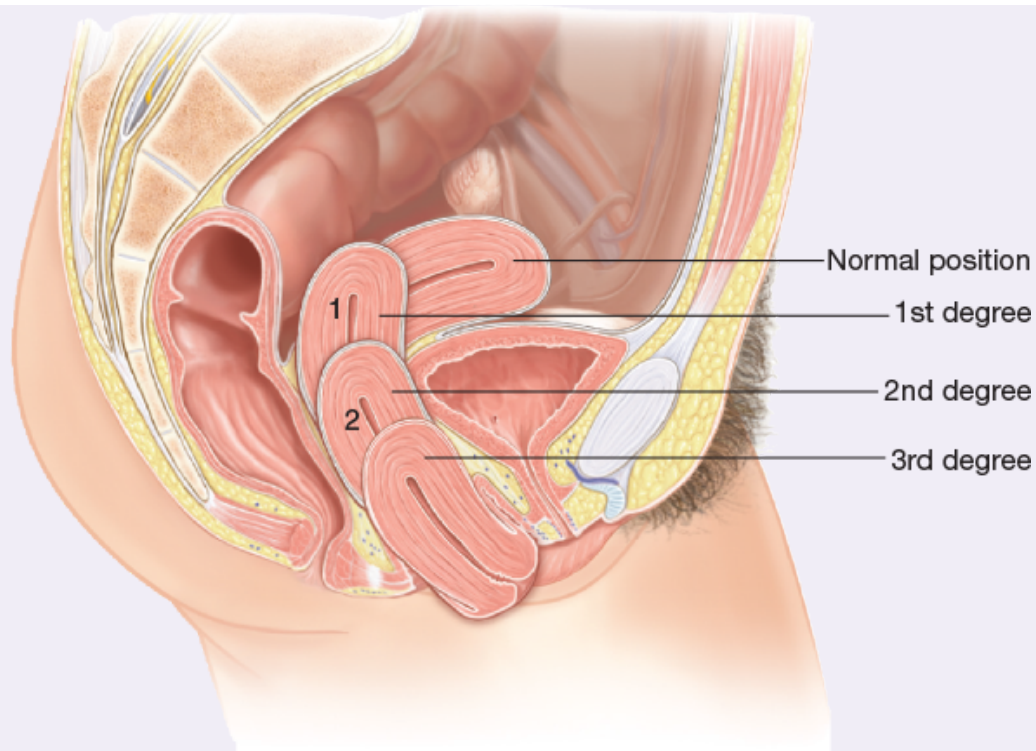

Prolapse of the Uterus

Prolapse of the uterus results from weakness of the supporting structures of the pelvic floor and is often associated with a cystocele and rectocele. In progressive stages, the uterus becomes retroverted and descends down the vaginal canal to the outside:

- In *first-degree prolapse*, the cervix is still well within the vagina.
- In *second-degree prolapse*, it is at the introitus.
- In *third-degree prolapse (procidentia)*, the cervix and vagina are outside the introitus.

TABLE 21-9. Adnexal Masses

Adnexal masses typically result from disorders of the fallopian tubes or ovaries. Three examples—often hard to differentiate—are described. Note that inflammatory disease of the bowel (such as diverticulitis), carcinoma of the colon, and a pedunculated myoma of the uterus may simulate an adnexal mass.



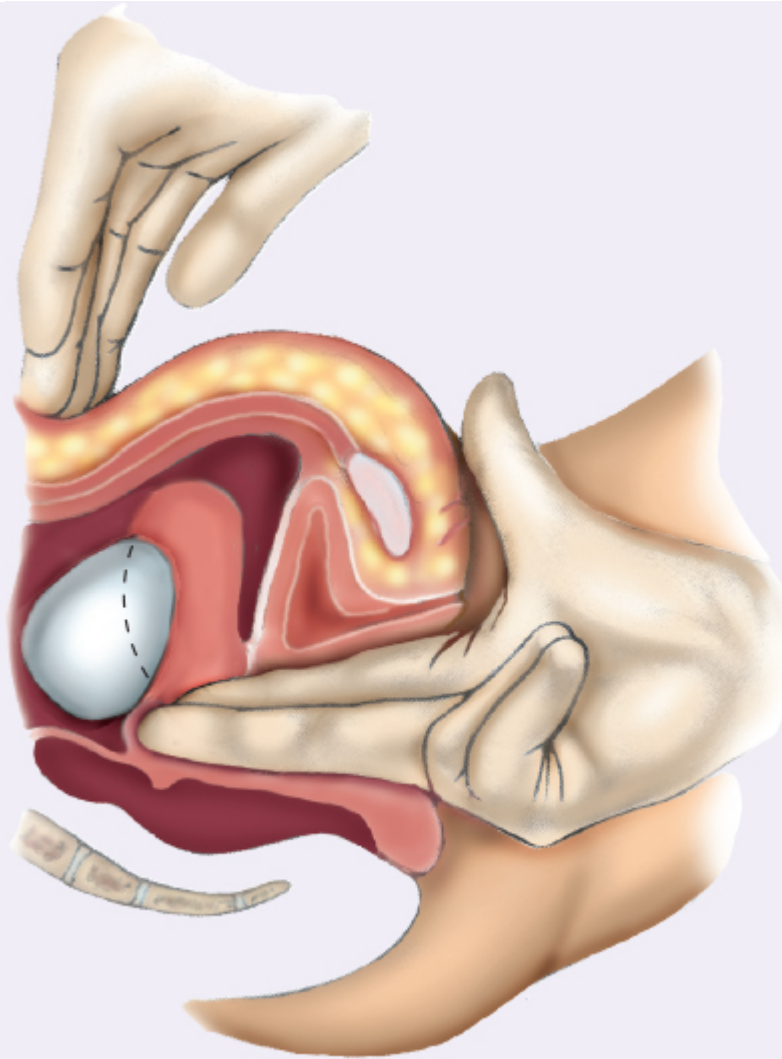

Ovarian Cysts and Ovarian Cancer

Ovarian cysts and tumors may cause adnexal masses on one or both sides. Later, they may extend out of the pelvis. Cysts tend to be smooth and compressible, tumors more solid and often nodular. Uncomplicated cysts are not usually tender.

Small (≤ 6 cm in diameter), mobile, cystic masses in a young woman are usually benign and often disappear after the next menstrual period. Diagnosis of polycystic ovary syndrome rests on exclusion of several endocrine disorders and two of the three features listed: ovulatory dysfunction, androgen excess (hirsutism, acne, alopecia, elevated serum testosterone), and confirmation of polycystic ovaries on ultrasound. Roughly half of affected women are obese, more than 40% have metabolic syndrome, and ~40% have impaired glucose tolerance or diabetes.^{20,21}

Ovarian cancer is relatively rare and usually presents at an advanced stage. Symptoms include pelvic pain, bloating, increased abdominal size, and urinary tract symptoms; often there is a palpable ovarian mass.¹⁹ Currently, there are no reliable screening tests. A strong family history of breast or ovarian cancer is an important risk factor but occurs in only 5% of cases.

Ectopic Pregnancy, Including Rupture

Ectopic pregnancy results from implantation of the fertilized ovum outside the endometrial cavity, primarily in the fallopian tube (90% of cases).^{12,13} Ectopic pregnancy occurs in 1%–2% of pregnancies worldwide and remains an important cause of maternal morbidity and mortality. Clinical presentation ranges from subacute, in ~80%–90% of cases, to shock from rupture and intraperitoneal hemorrhage (10%–30% of cases). Abdominal pain, adnexal tenderness, and abnormal uterine bleeding are the most common clinical features. In more than half of ectopic pregnancies, there is a palpable adnexal mass that is typically large, fixed, and ill-defined, at times with adherent omentum or small or large bowel. In milder cases, there may be a prior history of amenorrhea or other symptoms of a pregnancy.

Risk factors include tubal damage from PID, prior ectopic pregnancy, prior tubal surgery, age older than 35 yrs, presence of an IUD, subfertility (has altered tubal integrity), and assisted reproductive techniques.

Pelvic Inflammatory Disease

PID is due to “spontaneous ascension of microbes from the cervix or vagina to the endometrium, fallopian tubes, and adjacent structures.”²² 85% of cases involve STIs or bacterial vaginosis affecting the fallopian tubes (*salpingitis*) or the tubes and ovaries (*salpingo-oophoritis*), primarily *N. gonorrhoeae* and *C. trachomatis*. Hallmarks of acute disease are adnexal, cervical, and uterine compression tenderness. The diagnosis is imprecise, however—only 75% have confirmed pathogens on tubal laparoscopy. If not treated, a tubo-ovarian abscess may ensue; 18% of treated patients report infertility after 3 yrs. Infection of the fallopian tubes and ovaries may also follow childbirth or gynecologic surgery.

REFERENCES

1. Johnson CT, Hallock JL, Bienstock JL, et al., eds. Chapter 26: Anatomy of the female pelvis. *Johns Hopkins Manual of Gynecology and Obstetrics*. 5th ed. Philadelphia, PA: Wolters Kluwer/Lippincott Williams & Wilkins; 2015:338.
2. Tarnay CM. Chapter 42: Urinary incontinence and pelvic floor disorders. In: DeCherney AH, Nathan L, Laufer N, Roman AS, eds. *CURRENT Diagnosis & Treatment: Obstetrics & Gynecology*. 11th ed. New York: McGraw-Hill; 2013. Available at <http://accessmedicine.mhmedical.com/eresources.mssm.edu/content.aspx?bookid=498§ionid=41008634>. Accessed April 28, 2018.
3. Chumlea WC, Schubert CM, Roche AF, et al. Age at menarche and racial comparisons in U.S. girls. *Pediatrics*. 2003;111:110–113.
4. Finer LB, Philbin JM. Trends in ages at key reproductive transitions in the United States, 1951–2010. *Womens Health Issues*. 2014;24:e271–e279.

5. Kaplowitz P. Pubertal development in girls: secular trends. *Curr Opin Obstet Gynecol*. 2006;18(5):487–491.
6. Freeman EW, Sammel MD, Lin H, et al. Clinical subtypes of premenstrual syndrome and responses to sertraline treatment. *Obstet Gynecol*. 2011;118:1293–1300.
7. Pachman DR, Jones JM, Loprinzi CL. Management of menopause-associated vasomotor symptoms: current treatment options, challenges and future directions. *Int J Womens Health*. 2010;2:123–135.
8. North American Menopause Society. Estrogen and progestogen use in postmenopausal women: 2010 position statement of the North American menopause society. *Menopause*. 2010;17:242–255.
9. Hatzichristou D, Rosen RC, Derogatis LR, et al. Recommendations for the clinical evaluation of men and women with sexual dysfunction. *J Sex Med*. 2010;7(1 Pt 2):337–348.
10. Platano G, Margraf J, Alder J, et al. Psychosocial factors and therapeutic approaches in the context of sexual history taking in men: a study conducted among Swiss general practitioners and urologists. *J Sex Med*. 2008;5:2533–2556.
11. Kruszka PS, Kruszka SJ. Evaluation of acute pelvic pain in women. *Am Fam Physician*. 2010;82:141–147.
12. Orazulike NC, Konje JC. Diagnosis and management of ectopic pregnancy. *Women's Health (Lond)*. 2013;9:373–385.
13. Barnhart KT. Ectopic pregnancy. *N Engl J Med*. 2009;361:379–387.
14. International Pelvic Pain Society. History and physical. Pelvic pain assessment form. Available at <http://www.pelvicpain.org/Professional/Documents-and-Forms.aspx>. Accessed May 5, 2018.
15. Shin JH, Howard FM. Management of chronic pelvic pain. *Curr Pain Headache Rep*. 2011;15:377–385.
16. Wilson JF. In the clinic: vaginitis and cervicitis. *Ann Intern Med*. 2009;151:ITC3–1:ITC3–15; Quiz ITC3–16.
17. Eckhert LO. Acute vulvovaginitis. *N Engl J Med*. 2006;355:1244–1252.
18. Centers for Disease Control and Prevention. 2015 STD treatment guidelines. Updated January 25, 2017. Available at <https://www.cdc.gov/std/tg2015/default.htm>. Accessed April 27, 2018.
19. Jayson GC, Kohn EC, Kitchener HC, et al. Ovarian cancer. *Lancet*. 2014;384(9951):1376–1388.
20. Legro RS, Arslanian SA, Ehrmann DA, et al. Diagnosis and treatment of polycystic ovary syndrome: an Endocrine Society clinical practice guideline. *J Clin Endocrinol Metab*. 20(1398):4565.
21. Ehrmann LA. Polycystic ovary syndrome. *N Engl J Med*. 2005;96:593.
22. Brunham RC, Gottleib SL, Paavonen J. Pelvic inflammatory disease. *N Engl J Med*. 2015;372:2039–2048.
23. Bruni L, Barrionuevo-Rosas L, Albero G, et al. Human papillomavirus and related diseases in the world. Summary report 27 July 2017. Accessed May 2, 2018.
24. Siegel RL, Miller KD, Jemal A. Cancer statistics, 2018. *CA Cancer J Clin*. 2018;68: 7–30.
25. Centers for Disease Control and Prevention. Inside Knowledge: Get the Facts About Gynecologic Cancer. Available at URL: <https://www.cdc.gov/cancer/knowledge/provider-education/cervical/risk-factors.htm>. Accessed May 2, 2018.
26. Meites E, Kempe A, Markowitz LE. Use of a 2-dose schedule for human papillomavirus vaccination—updated recommendations of the advisory committee on immunization practices. *MMWR Morb*

Mortal Wkly Rep. 2016;65:1405–1408.

27. Meites E, Szilagyi PG, Chesson HW, et al. Human papillomavirus vaccination for adults: updated recommendations of the advisory committee on immunization practices. *MMWR.* 2019;68(32):698–702.
28. Sawaya GF, Kulasingam S, Denberg TD, et al; Clinical Guidelines Committee of American College of Physicians. Cervical cancer screening in average-risk women: Best practice advice from the clinical guidelines committee of the American college of physicians. *Ann Intern Med.* 2015;162:851–859.
29. Curry SJ, Krist AH, Owens DK, et al. Screening for cervical cancer: U.S. Preventive Services Task Force recommendation statement. *JAMA.* 2018;320:674–686.
30. Huh WK, Ault KA, Chelmow D, et al. Use of primary high-risk human papillomavirus testing for cervical cancer screening: interim clinical guidance. *J Low Genit Tract Dis.* 2015;19:91–96.
31. Qaseem A, Humphrey LL, Harris R, et al. Clinical Guidelines Committee of the American College of Physicians. Screening pelvic examination in adult women: a clinical practice guideline from the American College of Physicians. *Ann Intern Med.* 2014;161: 67–72.
32. Saslow D, Solomon D, Lawson HW, et al. American cancer society, American society for colposcopy and cervical pathology, and American society for clinical pathology screening guidelines for the prevention and early detection of cervical cancer. *CA Cancer J Clin.* 2012;62:147–172.
33. Rossouw JE, Anderson GL, Prentice RL, et al. Risks and benefits of estrogen plus progestin in healthy postmenopausal women: principal results From the Women’s Health Initiative randomized controlled trial. *JAMA.* 2002;288:321–333.
34. Grossman DC, Curry SJ, Owens DK, et al. Hormone therapy for the primary prevention of chronic conditions in postmenopausal women: U.S. Preventive services task force recommendation statement. *JAMA.* 2017;318:2224–2233.
35. ACOG Committee Opinion No. 565: Hormone therapy and heart disease. *Obstet Gynecol.* 2013;121:1407–1410.
36. Siegel RL, Miller KD, Jemal A. Cancer statistics, 2019. *CA Cancer J Clin.* 2019;69(1):7–34.
37. National Cancer Institute. BRCA Mutations: Cancer Risk and Genetic Testing. 2018. Available at <https://www.cancer.gov/about-cancer/causes-prevention/genetics/brca-fact-sheet>. Accessed March 2, 2019.
38. Grossman DC, Curry SJ, Owens DK, et al. Screening for ovarian cancer: U.S. Preventive services task force recommendation statement. *JAMA.* 2018;319(6):588–594.

CHAPTER 22

Anus, Rectum, and Prostate

The Bates' suite offers these additional resources to enhance learning and facilitate understanding of this chapter:

- *Bates' Pocket Guide to Physical Examination and History Taking*, 9th edition
- *Bates' Visual Guide to Physical Examination* (Vol. 14: Male Genitalia, Rectum, Anus, and Prostate; Vol. 15: Female Genitalia, Anus, and Rectum)
- thePoint online resources, for students and instructors:
<http://thepoint.lww.com>

ANATOMY AND PHYSIOLOGY

The *sigmoid colon* terminates at the *rectum*, the most distal part of the lower gastrointestinal (GI) tract, which extends from the *rectosigmoid junction* at the *sacral promontory*, anterior to the S3 vertebra, to the *anorectal junction*. The rectum then merges into the short segment of the *anal canal* (Fig. 22-1).

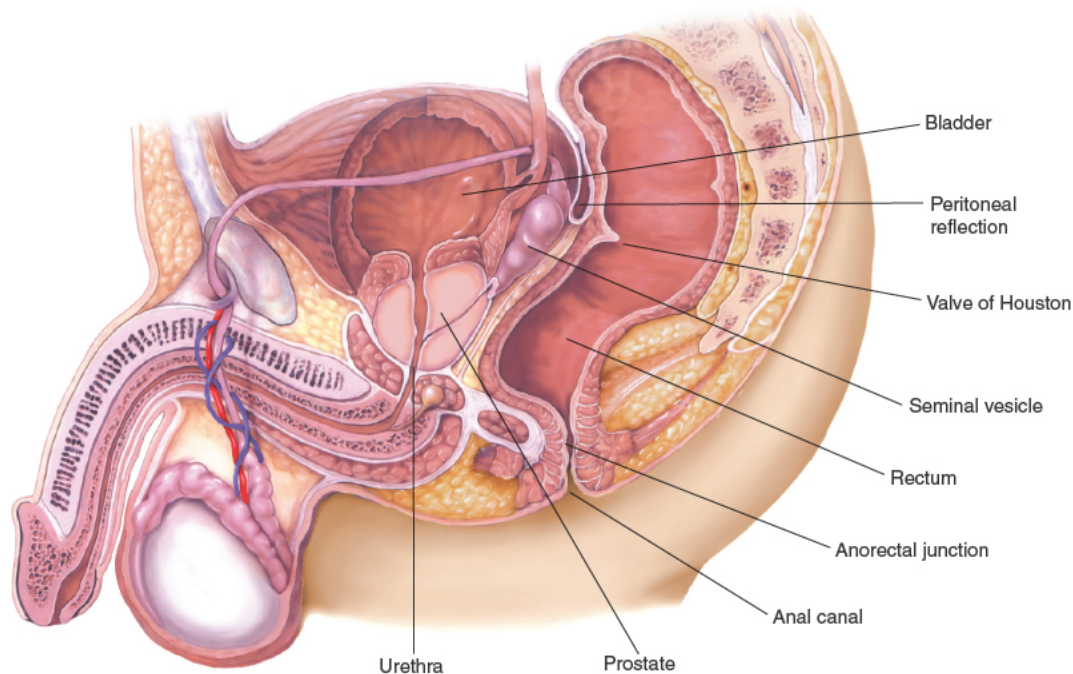

FIGURE 22-1. Anus, rectum and prostate in a man, sagittal view.

The *anus* extends proximally from the anorectal ring distally to the anal verge. The **anal verge** is the junction of hair-bearing and hairless skin at the external anus. Beyond the verge extending externally is the *perianal skin*, which is also referred to as the *anal margin*. The *external anal sphincter* is composed of skeletal muscle that is under voluntary control. The *internal anal sphincter* is an extension of the outer smooth muscle layer of the rectum and is under involuntary control. The *anorectal ring* can be palpated superior to the external anal sphincter.

Note carefully the angle of the anal canal, on a line roughly between the anus and umbilicus. Unlike the rectum, the canal is liberally supplied by somatic sensory nerves, and a poorly directed finger or instrument will produce pain.

A serrated line marking the change from skin to mucous membrane demarcates the anal canal from the rectum (Fig. 22-2). This *anorectal junction*, often called the *pectinate or dentate line*, is also the boundary between somatic and visceral nerve supplies and is where transitional columnar epithelium is adjacent to the distal squamous epithelium. It is easily visible on anoscopic or endoscopic examination but is not palpable.

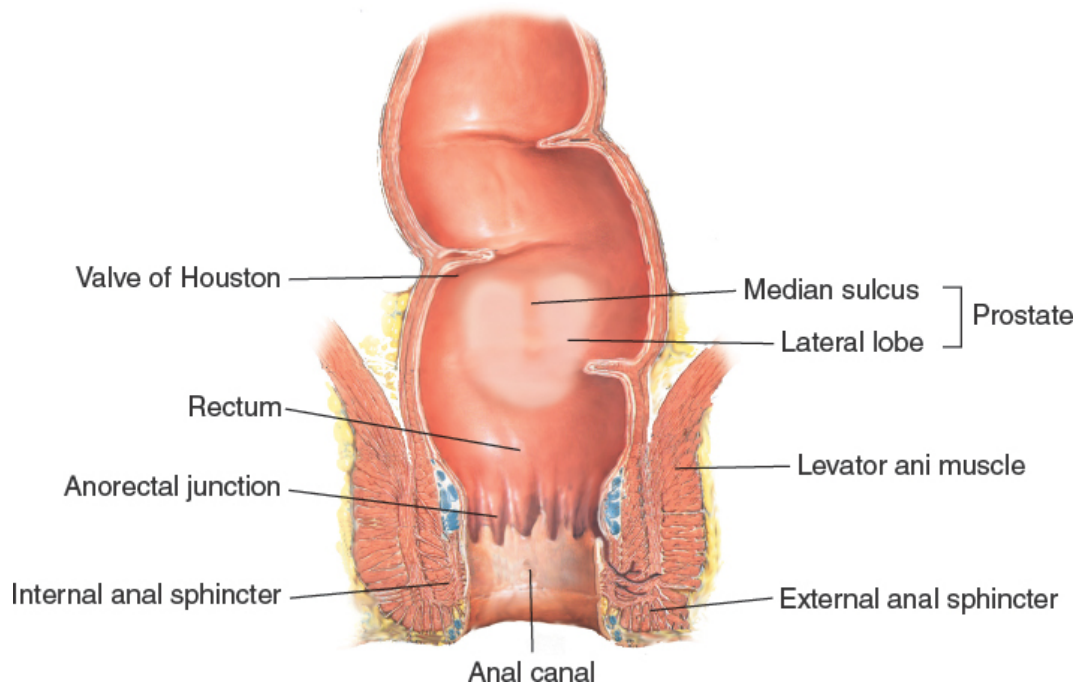

FIGURE 22-2. Anus and rectum, coronal view showing the anterior wall.

In the male, the prostate gland surrounds the urethra and lies next to the bladder outlet. The prostate gland is small during childhood, but, between puberty and approximately age 20 years, it increases roughly fivefold in size (to about the size of a chestnut). Prostate volume further expands as the gland becomes hyperplastic with age (see p. 743). The **base of the prostate gland** is the broad top and is directed upward near the inferior surface of the bladder. The greater part of this surface is directly continuous with the bladder wall (normally palpable during examination). The **apex of the prostate** is the pointed bottom of the gland and is in contact with the superior fascia of the urogenital diaphragm.

The prostate is divided into several lobes. The main mass of the prostate, the right and left *lateral lobes*, lie against the anterior rectal wall, where they are palpable as a rounded, heart-shaped structure approximately 2.5 cm long. They are separated by a shallow *median sulcus* or groove, also palpable. The posteromedial part of the lateral lobes that can be palpated through the rectum during an examination is often referred to as the *posterior lobe*. **Note that the anterior and median lobes of the prostate cannot be examined, as they are not in contact with the rectal wall.** The *seminal vesicles*, shaped like rabbit ears above the prostate, are also not normally palpable.

In the female, the uterine cervix usually is palpable through the anterior wall of the rectum.

The rectal wall contains three inward foldings, called *valves of Houston*. The lowest of these can sometimes be felt, usually on the patient's left. Most of the rectum that is accessible to digital examination does not have a peritoneal surface, except for the anterior rectum, which you may be able to reach with the tip of your examining finger.

There may be tenderness from peritoneal inflammation or nodularity if there are peritoneal metastases.

HEALTH HISTORY: GENERAL APPROACH

Similar to the approach to the rest of the GI tract, the clinical interview of patients presenting with symptoms concerning the rectosigmoid and anal areas requires a systematic approach. It is essential to think of diagnostic possibilities for these symptoms as you gather the patient's history. Some answers may not be readily given the sensitive nature of some etiologies, especially those that relate to sexual health and practices. In addition to symptoms from the lower GI tract, in men, pursue symptoms relating to the prostate.

See Chapter 19, Abdomen, pp. 624–625.

Because of its integral connection to male urinary function, the main questions for prostate health involve urinary habits. Focus on urinary symptoms related to obstruction, irritation, or blood in the urine (*hematuria*). A wide array of prostatic or urologic disease processes may cause these symptoms, but it is important to delineate the patient's specific complaint. Obstructive symptoms include difficulty starting or maintaining a stream of urine, a weak stream, or a sensation that the bladder is still filled with urine right after micturition (incomplete bladder emptying). Irritative urinary symptoms include dysuria, urinary frequency, and urinary urgency. It is also important to assess how often the patient wakes up at night to urinate and evaluate how annoying the urinary symptoms are.

Common or Concerning Symptoms

- Change in bowel habits; blood in the stool
- Pain with defecation; rectal bleeding or tenderness
- Anal warts or fissures
- Weak urinary stream
- Changes in urinary habits (frequency, urgency, intermittency) (see [Chapter 19](#), Abdomen, pp. 629–631)
- Burning with urination (*dysuria*) (see [Chapter 19](#), Abdomen, p. 630)
- Blood in the urine (*hematuria*) (see [Chapter 19](#), Abdomen, p. 631)

Change in Bowel Habits

Ask about any change in the frequency of bowel function, the size or caliber of the stools, diarrhea or constipation, or any abnormal color of the stools. Return to the discussion on p. 627 of these symptoms as well as queries about blood in the stool, ranging from black tarry stools (*melena*), to bloody stools (*hematochezia*), to bright-red blood per rectum. Also ask about the presence of mucus in the stool.

See [Table 19-4](#), Constipation, p. 662, and [Table 19-5](#), Black and Bloody Stool, p. 663.

Change in stool caliber, especially pencil-thin stools, may warn of colon cancer. Blood in the stool may be from polyps, hemorrhoids, GI bleeding, or carcinoma; mucus may accompany villous adenoma, intestinal infections, *inflammatory bowel disease (IBD)*, or *irritable bowel syndrome (IBS)*.

Be sure to ask about any personal or family history of colonic polyps or colorectal cancer. Is there any family or personal history of IBD?

Affirmative answers to these questions indicate increased risk for colorectal cancer and need for further testing. (See [Chapter 19](#), Abdomen, pp. 652–653.)

Pain on Defecation

Is there any pain on defecation? Any itching? Any extreme tenderness in the anus or rectum? Is there mucopurulent discharge or bleeding? Any ulcerations? Does the patient have receptive anal intercourse?

Anorectal pain, tenesmus, or discharge and/or bleeding suggest *proctitis*. Causes include IBD; sexually transmitted infections (STIs), such as gonorrhea, chlamydia, lymphogranuloma venereum, herpes simplex, or chancres of primary syphilis (see [Table 20-1](#), Sexually Transmitted Infections of Male Genitalia, p. 691); trauma from receptive anal intercourse; bacterial infections; and radiation therapy.

Anal Warts and Fissures

Is there any history of anal warts or anal fissures?

Genital warts may arise from human papillomavirus (HPV) or condylomata lata in secondary syphilis. **Anal fissures** are seen in proctitis and Crohn disease.

Weak Urinary Stream

In men, review the pattern of urination (see p. 630). Does the patient have difficulty starting or holding back the urine stream? Is the flow weak? Does he have intermittency, or a stream that starts/stops during urination? What about frequent urination, especially at night? Is there any blood in the urine?

These genitourinary symptoms suggest benign prostatic hyperplasia (BPH), especially in men older than 70 years.¹

The American Urological Association (AUA) Symptom Score helps quantify BPH severity and guide management decisions.² See [Table 22-1](#), BPH Symptom Score: American Urological Association, p. 740.

Advanced prostate cancer can cause urinary symptoms and back pain.

Blood in the urine can be caused by BPH; urolithiasis; urinary tract infections; or prostate, bladder, or kidney cancer.

Also, in men, has there been sudden onset of irritative urinary tract symptoms (frequency, urgency, pain with urination), perineal and low back pain, malaise, fever, or chills?

These symptoms suggest possible acute prostatitis.

PHYSICAL EXAMINATION: GENERAL APPROACH

Before beginning the examination, it is important to let the patient know that you will be examining the anorectal area, as this examination can be very sensitive and a source of discomfort. In men, the addition of the prostate assessment adds extra time to what may already be unwelcome. When deciding if anorectal and prostate examination is warranted, it is important to take health history and age into account. In young patients without any urinary complaints related to the prostate, anorectal and prostate examination is rarely indicated. In older patients who have symptoms consistent with BPH, a prostate examination should be part of the normal physical examination.

Although the rectal and prostate examination may cause discomfort, it is rarely painful. Thus, the approach to this section of the examination requires effective and constant communication about what is about to happen as well as the expected outcomes of the examination. Be sure to warn the patient about what he or she may feel—including pressure, wetness from the lubricant, possible discomfort, and the slow gentle movement of your examining finger.

TECHNIQUES OF EXAMINATION

Key Components of the Anorectal and Prostate Examination

- Properly position the patient for the examination (side lying preferred).
- Inspect the sacrococcygeal and perianal areas (lesion, ulcer, inflammation, rash, excoriation).
- Inspect the anus (lesion, mass, skin breakdown).
- Perform a digital rectal examination:
 - Assess anal sphincter tone.
 - Palpate the anal canal and rectal surface (mass, tenderness, mucosal breaks, nodule, irregularities, induration).
 - In persons with prostates, palpate the prostate gland (size, shape, mobility, consistency, nodule, tenderness).

Patient with a Prostate

Choose one of several *suitable patient positions* for conducting the examination, with input from the patient when needed. Usually, the side-lying position ([Fig. 22-3](#)) with the hips and knees partially flexed is satisfactory and allows good visualization of the perianal and sacrococcygeal areas. Some clinicians ask the patient to stand and lean forward with the upper body resting across the examining table and hips flexed, although this can seem less dignified. In either position, your examining finger cannot reach the full length of the rectum.



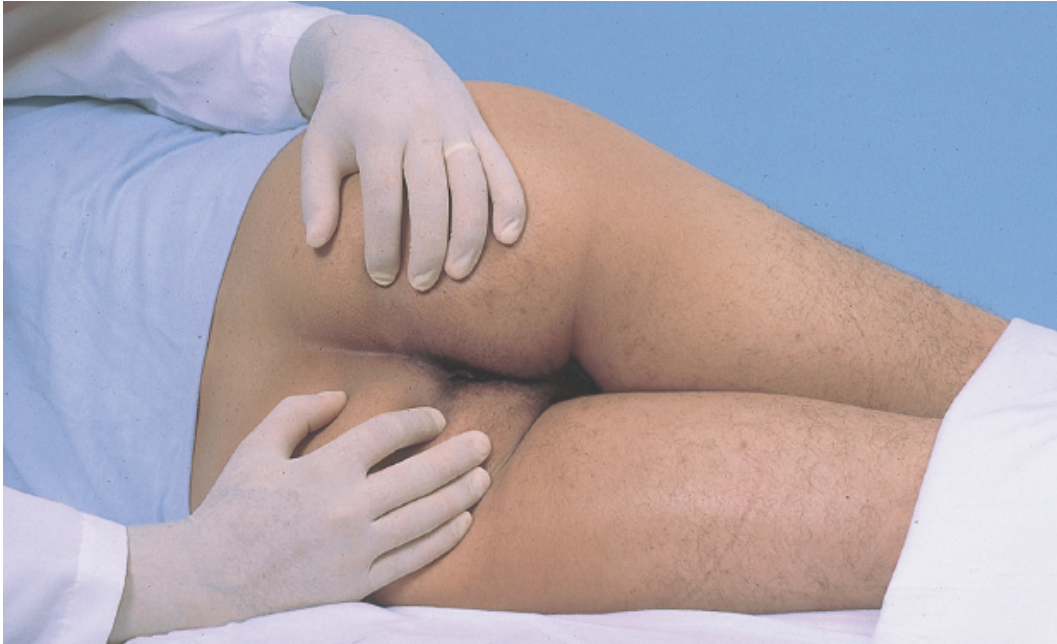

FIGURE 22-3. Positioning the patient on the left side for the anorectal examination.

Ask the patient to lie on his left side with his buttocks close to the edge of the examining table near you. Partially flexing the patient's hips and knees, especially in the upper leg, stabilizes his position and improves visibility. Drape the patient appropriately and adjust the light to ensure good visualization of the perirectal and anal area. Glove your hands and spread the buttocks apart.

- *Inspect the sacrococcygeal and perianal areas for lesions, ulcers, inflammation, rashes, or excoriations. Adult perianal skin is normally more pigmented and somewhat coarser than the skin over the buttocks. Palpate any abnormal areas, noting masses or tenderness.*

*Anal and perianal lesions include symptomatic **hemorrhoids**, perianal abscesses/ **anal fistulas**, anorectal, rashes, skin tags, anal fissures, anal **condylomas** (warts). A linear crack or tear suggests *anal fissure* from large, hard stools, IBD, or STIs. Consider **pruritus ani** if there is swollen, thickened, fissured perianal skin with excoriations.*

- *Examine the anus and rectum and perform a digital rectal examination (DRE). First inspect the anus noting any external lesions, masses, or areas*

of skin breakdown. Lubricate your gloved index finger, and explain to the patient that you are going to perform a DRE. The patient will feel some pressure but should not feel pain. Place the pad of your gloved and lubricated finger over the anus (Fig. 22-4A). The sphincter will initially tighten, and, as it gradually relaxes, gently insert your fingertip into the anal canal (Fig. 22-4B). Proceed in the general direction of the umbilicus. Palpate circumferentially noting any masses, areas of tenderness, or breaks in the mucosa.

A tender fluctuant mass with overlying redness and induration is suggestive of a *perirectal/perianal abscess*. These patients may or may not have accompanying systemic signs of infection such as fever or chills. Chronic abscesses with persistent drainage from an external opening on the skin surface represent a *perirectal fistula*. Fistulas may ooze blood, pus, or feculent mucus. Such patients should be referred to an appropriate specialist for further evaluation.

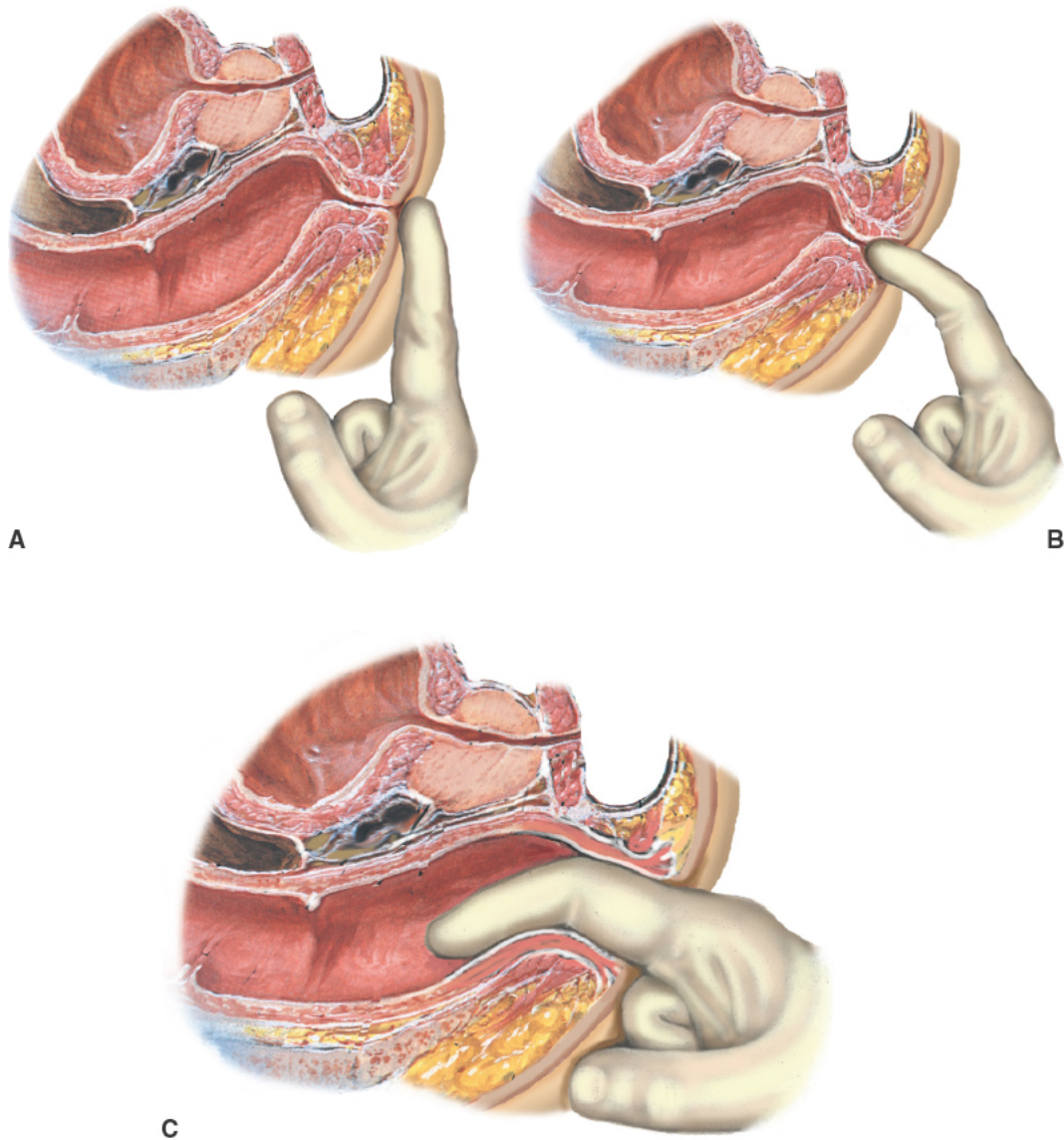

FIGURE 22-4. Digital rectal examination. **A.** Placing the pad of a gloved and lubricated index finger on the anus. **B.** Gradually inserting the examining finger in the anus as the sphincter relaxes. **C.** Palpating the rectal surface (sagittal view).

- *Ask the patient to squeeze the external anal sphincter* to assess muscular tone. Normally, the muscles of the anal sphincter close snugly around your finger. Initial resting tone reflects the integrity of the internal anal sphincter.

Sphincter tightness may occur with anxiety, inflammation, or scarring. Sphincter laxity occurs in neurologic diseases, such as S2–S4 cord lesions, and signals possible changes in the urinary

sphincter and detrusor muscle. Consider testing perianal sensation.

Occasionally, severe tenderness prevents entry and internal examination. Do not apply force. Instead, place your fingers on both sides of the anus, gently spread the orifice, and ask the patient to bear down.

- *Palpate the rectal surface.* Insert your finger into the rectum as far as possible. Rotate your hand clockwise to palpate as much of the rectal surface as possible on the patient's right side, then counterclockwise to palpate the surface posteriorly and on the patient's left side (see Fig. 22-4C). Note any masses with irregular borders suspicious for rectal cancer (Fig. 22-5), nodules, irregularities, or induration. To bring a possible lesion into reach, take your finger off the rectal surface, ask the patient to bear down, and palpate again.

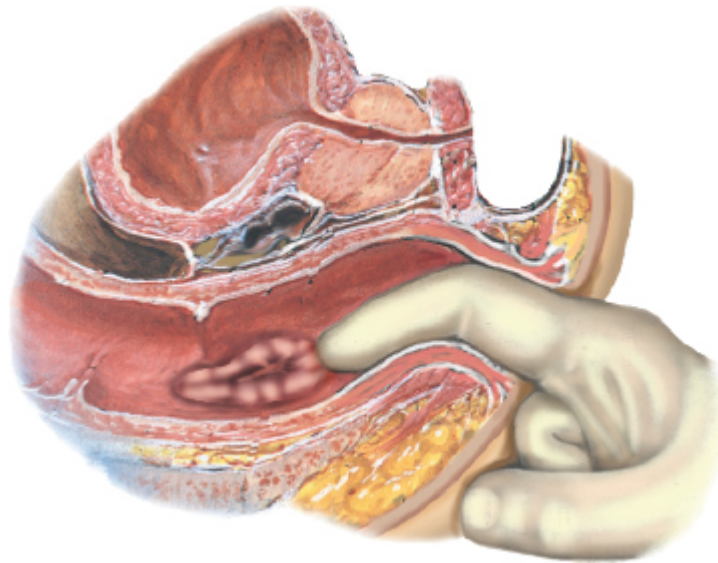

FIGURE 22-5. Palpable rectal cancer.

- *Palpate the prostate gland.* Rotate your hand further counterclockwise so that your finger can examine the posterior surface of the prostate gland (Fig. 22-6A). By turning your body slightly away from the patient, you can feel this area more easily. Tell the patient that examining his prostate gland may prompt in him an urge to urinate.

See [Table 22-2, Abnormalities of the Anus, Surrounding Skin, and Rectum](#), pp. 741–742.

Sweep your finger carefully over the prostate gland, identifying its lateral lobes and the groove of the **median sulcus** between them ([Fig. 22-6B](#)). Note the size, shape, mobility, and consistency of the prostate, and identify any nodules or tenderness. The normal prostate is rubbery and nontender, with no evidence of fixation to the surrounding tissues. Take note of any asymmetry, such as a difference in firmness or size between each lobe. If possible, extend your finger above the prostate to the region of the seminal vesicles and the peritoneal cavity and sweep the anterior wall. Note any nodules or tenderness. This can be difficult in patients with an enlarged prostate.

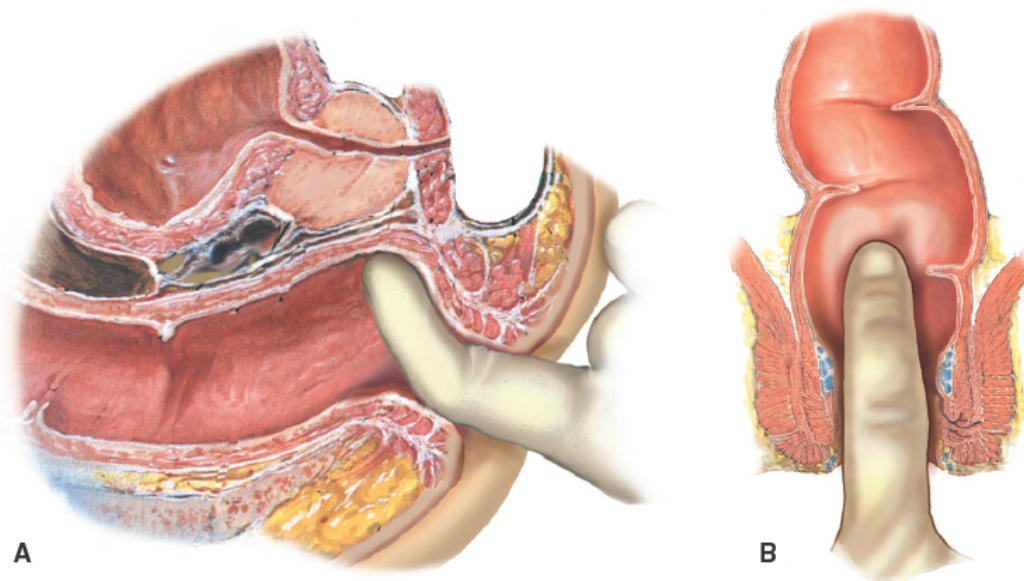

FIGURE 22-6. Prostate examination. **A.** Palpating posterior surface of prostate gland (sagittal view). **B.** Palpating lateral lobes and median sulcus of prostate gland (coronal view showing anterior rectal wall).

See [Table 22-3, Abnormalities of the Prostate](#), p. 743.

Findings include a rectal “shelf” of peritoneal metastases (see p. 742) or the tenderness of peritoneal inflammation.

Gently withdraw your finger, and wipe the anal area or give the patient a disposable absorbent paper. Note the appearance of any fecal matter on

your glove.

Patient without a Prostate (Woman or Man with Prostatectomy)

The rectum is usually examined after examining the female genitalia while the woman is in the lithotomy position. This position allows you to conduct the bimanual examination, delineate a possible adnexal or pelvic mass, test the integrity of the rectovaginal wall, and may help you to palpate a cancer high in the rectum.

See Techniques of Examination in Chapter 21, Female Genitalia, pp. 708–714.

If only a rectal examination is needed, the lateral position is satisfactory and affords a better view to the perianal and sacrococcygeal areas. Use the same techniques for examination that you use for men. Note that the cervix is readily palpated through the anterior rectal wall. Sometimes, a retroverted uterus is also palpable. Do not mistake either of these, or a vaginal tampon, for a suspicious mass.

For those with prostatectomies, use the examining positions and techniques described above in “Patient with a Prostate.”

RECORDING YOUR FINDINGS

Note that initially you may use sentences to describe your findings; later you will use phrases.

Recording the Anus, Rectum, and Prostate Examination

“No perirectal lesions or fissures. External sphincter tone intact. Rectal vault without masses. Prostate smooth, symmetric and nontender with palpable median sulcus. (Or, in a female, uterine cervix nontender.) Stool brown; no fecal blood.”

OR

“Perirectal area inflamed; no ulcerations, warts, or discharge. Unable to examine external sphincter, rectal vault, or prostate because of spasm of external sphincter and marked inflammation and tenderness of anal canal.”

OR

“No perirectal lesions or fissures. External sphincter tone intact. Rectal vault without masses. Left lateral prostate lobe with 1 × 1 cm firm, hard nodule near the apex; right lateral lobe smooth; median sulcus obscured. Stool brown; no fecal blood.”

These findings suggest proctitis from infectious cause.

These findings are suspicious for prostate cancer.

HEALTH PROMOTION AND COUNSELING: EVIDENCE AND RECOMMENDATIONS

Important Topics for Health Promotion and Counseling

- Prostate cancer

Prostate Cancer

Epidemiology.

Prostate cancer is the most frequently diagnosed non-skin cancer in the United States and the second leading cause of cancer death in men.³ The American Cancer Society estimated that in 2018 there would be 164,900 new cases of prostate cancer and 29,430 prostate cancer deaths. The overall lifetime risk of being diagnosed with prostate cancer is about 1 in 9, while the risk of dying from prostate cancer is less than 1 in 30.⁴ Age, ethnicity, and

family history are the strongest risk factors for prostate cancer. Prostate cancer is rare before age 40 years; however, incidence rates begin increasing rapidly after age 50 years, and the median age at diagnosis is 66 years. African American men have the highest incidence and mortality rates from prostate cancer in the United States and, compared to white men, are more likely to present before age 50 and with advanced-stage cancers. Family history of prostate cancer is associated with increased cancer risk, particularly when multiple first-degree relatives have been diagnosed and/or the relative's cancer was early onset (\leq age 55).⁵ Although the evidence is less convincing, other potential risk factors include Agent Orange (dioxin) exposure among Vietnam veterans, diets high in animal fat, obesity, cigarette smoking, and cadmium exposure.⁶ However, BPH, a common finding in older men, is not a risk factor for prostate cancer.

For colorectal cancer prevention and screening, see Chapter 19, Abdomen, pp. 652–653. For counseling for sexually transmitted infections, see Chapter 6, Health Maintenance and Screening, pp. 180–183.

Prevention.

There is no convincing evidence that any lifestyle modification, such as consuming diets high in fruits and vegetables or increasing physical activity, can prevent prostate cancer. Similarly, there is no evidence that chemoprevention with dietary supplements such as the antioxidant vitamin E or the micronutrient selenium can prevent cancer.⁷ While chemoprevention with medications such as the 5 α -reductase inhibitors (5-ARIs) finasteride and dutasteride does reduce the incidence of prostate cancer, there is no evidence as to whether they can reduce prostate cancer mortality.^{8,9} The U.S. Food and Drug Administration has recommended against using these medications for chemoprevention.¹⁰

Screening.

The *prostate-specific antigen (PSA)* blood test is the primary prostate cancer screening test. However, concerns have been raised about overdiagnosis—finding cancers that would not otherwise be detected during a man's lifetime. Additionally, for many years, most men with a low-risk cancer underwent potentially unnecessary treatments, such as surgery and radiation, that can have harmful complications.¹¹ Although screening has been recommended by

some professional organizations since the early 1990s, the first results from randomized, controlled screening trials were not published until 2009.^{12,13} The European Randomized Study of Screening for Prostate Cancer (ERSPC) randomized over 160,000 men ages 55 to 69 years in seven European countries to receive either PSA screening alone every 2 to 4 years or usual care. After 13 years of follow-up, investigators found that screening reduced the relative risk of dying from prostate cancer by 20%.¹⁴ The absolute risk reduction was a little over 1 in 1,000, meaning that about 800 men needed to be screened to prevent 1 prostate cancer death. Screening in ERSPC was associated with a 57% increased risk for being diagnosed with prostate cancer. An American study, the Prostate, Lung Colorectal, and Ovarian Cancer Screening Trial (PLCO) randomized over 75,000 men ages 50 to 74 to receive either annual PSA testing and digital rectal examination (DRE) or usual care. The study found no prostate-cancer mortality benefit for screening, although screened patients had a 12% increased risk for cancer diagnosis.¹⁵ However, the validity of the PLCO results has been questioned because many of the participants had already been screened before the study began, most men in the control group were also being screened during the study, and only a fraction of men with abnormal PSA tests underwent biopsy. These factors created biases toward finding no benefit for screening.

Recommendations.

Major professional organizations, including the U.S. Preventive Services Task Force, the American Cancer Society (ACS), and the American Urological Association (AUA) have all issued guidelines in recent years, summarized in [Box 22-1](#).^{16–18}

Box 22-1. Prostate Cancer Screening Guidelines				
	United States Preventive Services Task Force (2018)	American Cancer Society (2012)	American Urological Association (2013)	
Shared decision making	Yes	Yes (consider using decision aid)	Yes	
Age to begin				

offering screening	55	50 yrs	55 yrs
Average-risk	No recommendation	40–45 yrs	40 yrs
High-risk			
Age to stop offering screening	69	Life expectancy <10 yrs	Life expectancy <10 yrs
Screening tests	PSA	PSA DRE (optional)	PSA DRE (optional)
Frequency of screening	No recommendation	Annual (biennial when PSA <2.5 ng/mL)	Every 2 yrs may be preferable
Biopsy referral criteria	No recommendation	PSA ≥4 ng/mL Abnormal DRE Individualized risk assessment for PSA levels 2.5–4 ng/mL	No specific PSA level, consider using biomarkers, imaging, and risk calculators to inform biopsy decisions

PSA, prostate-specific antigen; DRE, digital rectal examination.

Shared Decision Making.

Shared decision making is a process in which clinicians and patients work together to make health decisions based on the best available evidence and patient preferences and values. Providers are encouraged to support shared decision making because prostate cancer screening decisions involve weighing tradeoffs between potential benefits and harms. Supporting patients in shared decision making, though, can be challenging because of limited provider time for discussing these issues. One strategy, recommended by the ACS, is to use patient decision aids, which can be provided in advance of a clinic visit.¹⁷ Decision aids are educational tools that present facts about prostate cancer, discuss the options for screening and treatment (including their potential benefits and harms), elicit patient values and preferences for the potential outcomes, and provide guidance for discussing screening with a provider. Studies have shown that using decision aids increases knowledge, reduces uncertainty about making decisions, and increases engagement in the decision-making process, although the effect on getting tested has been

variable.¹⁹ Box 22-2 lists some publicly available decision aids for prostate cancer screening.

Box 22-2. Decision Aids for Prostate Cancer Screening

Testing for Prostate Cancer, American Cancer Society: http://www.cancer.org/acs/groups/content/@editorial/documents/document/acspc-024618.pdf
Prostate Cancer Screening: Centers for Disease Control and Prevention 2018 (see also websites for African Americans and Hispanic Americans): https://www.cdc.gov/cancer/prostate/basic_info/index.htm
Prostate Cancer Screening: Should you get a PSA test?, Mayo Clinic: http://www.mayoclinic.org/diseases-conditions/prostate-cancer/in-depth/prostate-cancer/art-20048087
Decision Aid Tool: Cancer Screening with PSA Testing, American Society of Clinical Oncology: https://www.asco.org/sites/new-www.asco.org/files/content-files/practice-and-guidelines/documents/2012-psa-pco-decision-aid.pdf

All websites accessed March 2, 2019.

Table 22-1. BPH Symptom Score: American Urological Association

Score or ask the patient to score each of the questions below. Higher scores (maximum 35) indicate more severe symptoms; scores ≤ 7 are considered mild and generally do not warrant treatment.²⁰

		Less Than 1 Time in 5	Less Than Half the Time	About Half the Time	More Than Half the Time	Almost Always	Total Points for Each Row
PART A	Not at All						
1. Incomplete emptying: Over the past month, how often have you had a sensation of not emptying your bladder completely after you finished urinating?	0	1	2	3	4	5	
2. Frequency: Over the past month, how often have you had to urinate again <2 hrs after you finished urinating?	0	1	2	3	4	5	
3. Intermittency: Over the past month, how often have you stopped and started again several times when you urinated?	0	1	2	3	4	5	
4. Urgency: Over the past month, how often have you found it difficult to postpone urination?	0	1	2	3	4	5	
5. Weak stream: Over the past month, how often have you had a weak urinary stream?	0	1	2	3	4	5	
6. Straining: Over the past month, how often have you had to push or strain to begin urination?	0	1	2	3	4	5	
PART B	None	1 Time	2 Times	3 Times	4 Times	5 Times	Points for Part B
7. Nocturia: Over the past month, how many times did you most typically get up to urinate from the time you went to bed at night until the time you got up in the morning?	0	1	2	3	4	5	

TOTAL PARTS A and B (maximum 35)_____

Source: Adapted from Madsen FA, Bruskewitz RC. *Urol Clin North Am.* 1995;22(2):291–298. Copyright © 1995 Elsevier. With permission.

Table 22-2. Abnormalities of the Anus, Surrounding Skin, and Rectum

Pilonidal Cyst and Sinus

Location



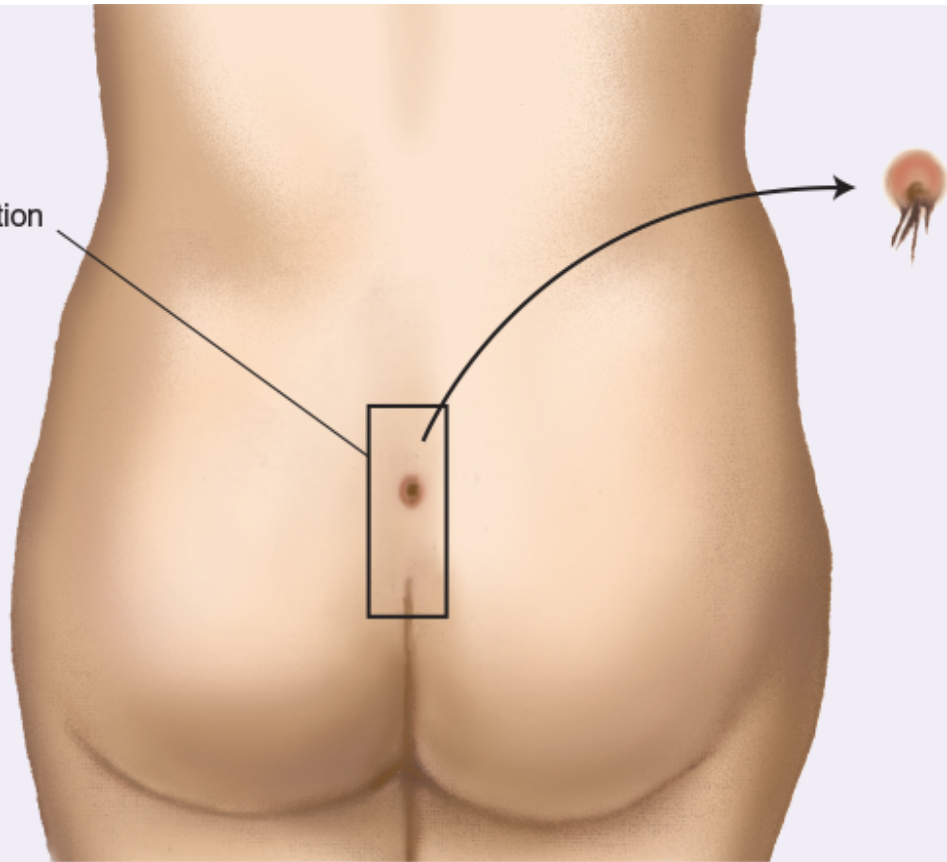

A pilonidal cyst is a fairly common, probably congenital, abnormality located in the midline natal cleft. Look for the opening of a sinus tract, sometimes with a small tuft of hair surrounded by a halo of erythema. Pilonidal cysts are generally asymptomatic, except for slight drainage, but abscess formation and secondary sinus tracts may occur.

External Hemorrhoids (*Thrombosed*)



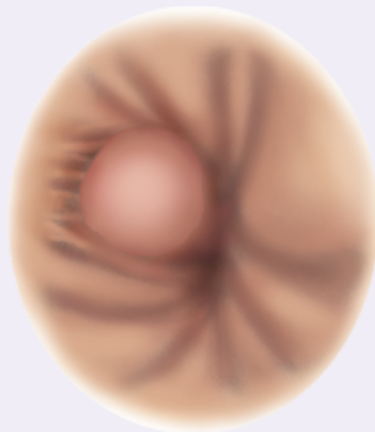

External hemorrhoids are dilated hemorrhoidal veins that originate below the pectinate line that are covered with skin. They seldom produce symptoms unless thrombosis occurs.

Thrombosis causes acute local pain that increases with defecation and sitting. A tender, swollen, bluish, ovoid mass is visible at the anal margin.

Internal Hemorrhoids (*Prolapsed*)



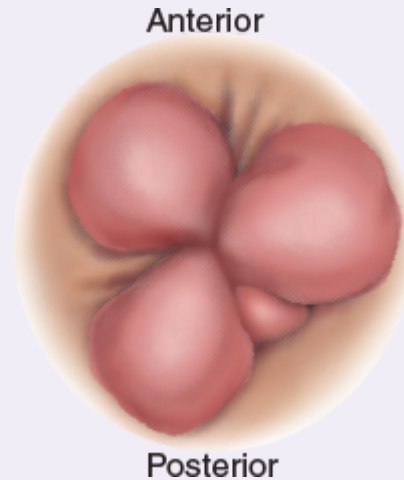

Internal hemorrhoids are enlargements of the normal vascular cushions located above the pectinate line, usually not palpable. Internal hemorrhoids may cause bright-red bleeding, especially during defecation. They may also prolapse through the anal canal and appear as reddish, moist, protruding masses, typically located in one or more of the positions illustrated.

Prolapse of the Rectum



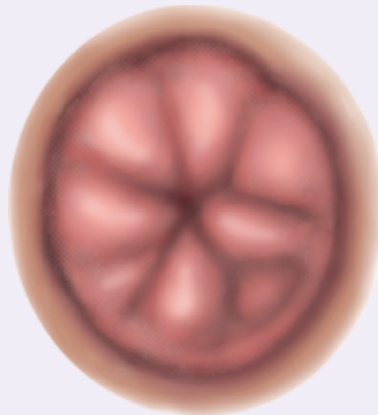

On straining for a bowel movement, the rectal mucosa, with or without its muscular wall, may prolapse through the anus, telescoping through the anal verge. A prolapse involving only mucosa is relatively small and shows radiating folds, as illustrated. When the entire bowel wall is involved, the prolapse is larger and covered by concentrically circular folds.

Anal Fissure



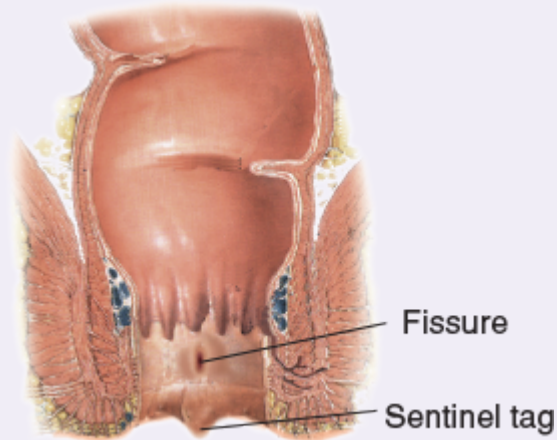

An anal fissure is a very painful tear/ulceration of the anoderm, found most commonly in the midline posteriorly, less commonly in the midline anteriorly. Its long axis lies longitudinally. There may be a swollen “sentinel” skin tag just below it. Gentle separation of the anal margins may reveal the lower edge of the fissure. The sphincter is spastic; the examination is painful. An examination under anesthesia may be necessary to fully characterize the lesion.

Polyps of the Rectum



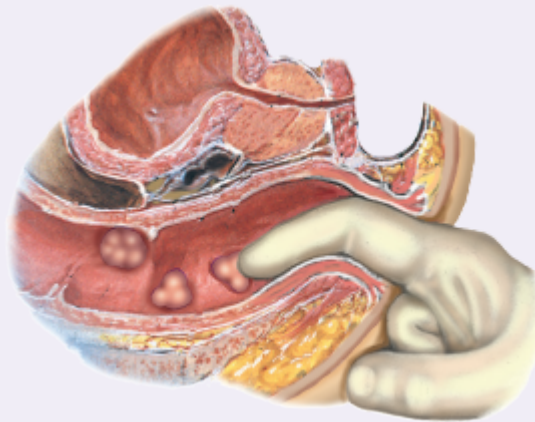

Polyps of the rectum are fairly common. Variable in size and number, they can develop on a stalk (pedunculated) or lie on the mucosal surface (sessile). They are soft and may be difficult or impossible to feel even when in reach of the examining finger. Endoscopy and biopsy are needed for differentiation of benign from malignant lesions.

Anorectal Fistula



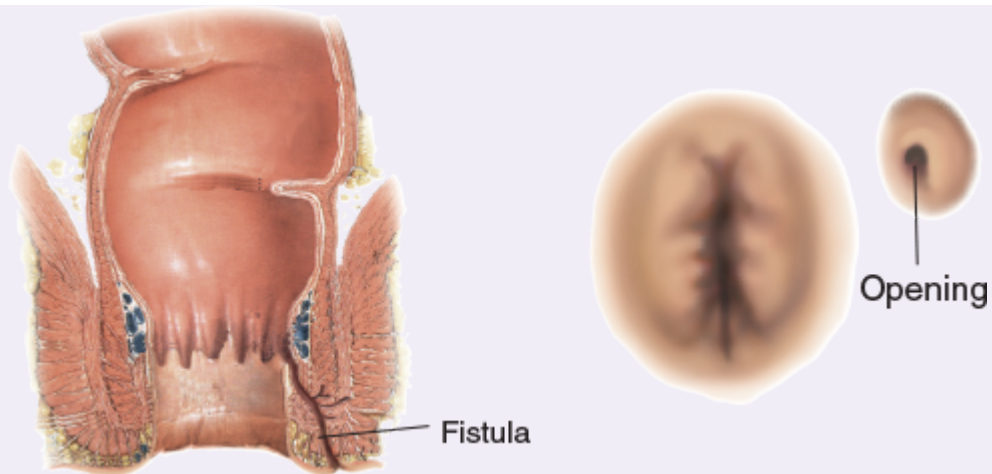

An anorectal fistula is an abnormal connective tract that originates from anal glands to an external opening on the skin (as shown here). Fistulas are the result of previous anorectal abscess/infections. Look for the fistulous opening or openings anywhere in the skin around the anus.

Cancer of the Rectum



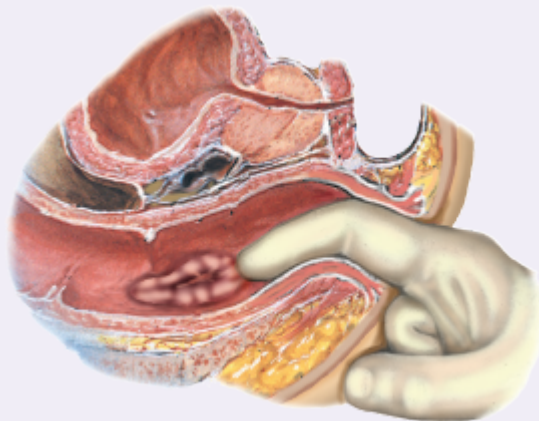

Illustrated here is the firm, nodular, rolled edge of an ulcerated cancer.

Rectal Shelf



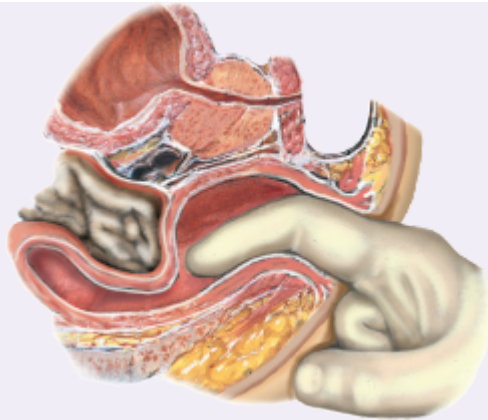

Widespread peritoneal metastases from any source may develop in the area of the peritoneal reflection anterior to the rectum. A firm to hard nodular rectal “shelf” may be just palpable with the tip of the examining finger. In a woman, this shelf of metastatic tissue develops in the rectouterine pouch, behind the cervix and the uterus.

Table 22-3. Abnormalities of the Prostate

Normal Prostate Gland



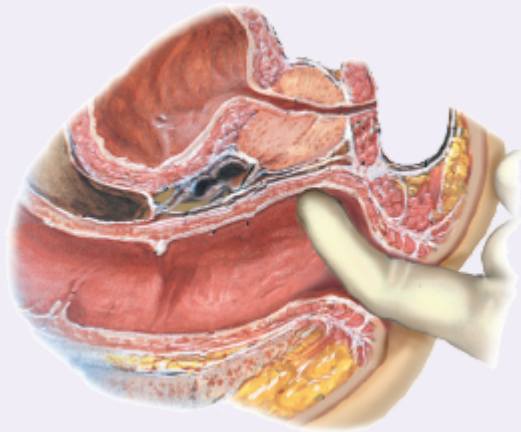

As palpated through the anterior rectal wall, the normal prostate is a rounded, heart-shaped structure approximately 2.5 cm long. The median sulcus can be palpated between the two lateral lobes. Only the posterior surface of the prostate is palpable. Anterior and central lesions, including those that obstruct the urethra, are not detectable by physical examination as they are not in contact with the rectal wall.

Prostatitis

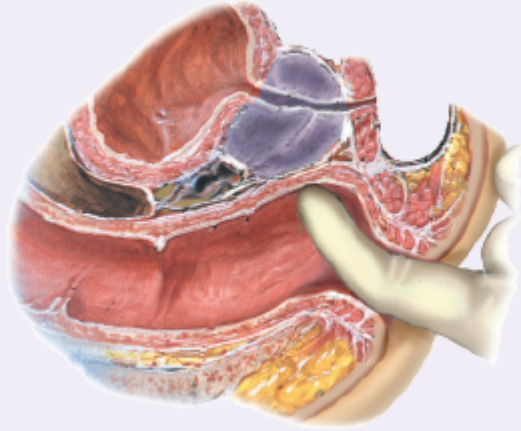

Acute bacterial prostatitis, illustrated here, presents with fever and urinary tract symptoms such as frequency, urgency, dysuria, incomplete voiding, and sometimes low back pain. The gland feels tender, swollen, “boggy,” and warm. Examine it gently as it can be extremely tender and painful for the patient. More than 80% of infections are caused by gram-negative aerobes such as *Escherichia coli* and *Enterococcus* and *Proteus* spp. In men younger than age 35 yrs, consider sexual transmission of *Neisseria gonorrhea* and *Chlamydia trachomatis*.

Chronic bacterial prostatitis is associated with recurrent urinary tract infections, usually from the same organism. Men may be asymptomatic or have symptoms of dysuria or mild pelvic pain. The prostate gland may feel normal, without tenderness or swelling. Cultures of prostatic fluid usually show infection with *E. coli*.

It may be challenging to distinguish these conditions from the more common chronic pelvic pain syndrome, seen in up to 80% of symptomatic men who report obstructive or irritative symptoms on voiding but show no evidence of prostate or urinary tract infection. Physical examination findings are not predictable, but examination is needed to assess any prostate induration or asymmetry suggestive of more acute processes, benign prostatic hyperplasia (BPH), or carcinoma.

Benign Prostatic Hyperplasia



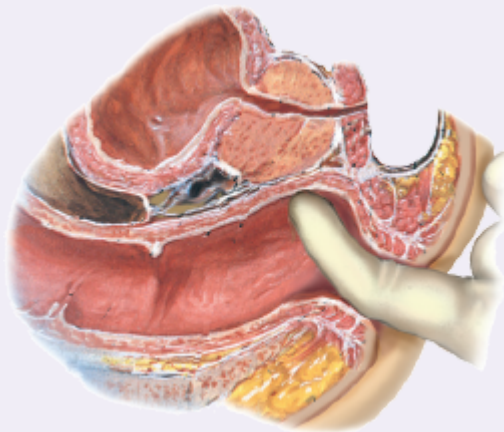

BPH is a nonmalignant enlargement of the prostate gland that increases with age, present in more than 50% of men by age 50 yrs. Symptoms arise both from smooth-muscle contraction in the prostate and bladder neck and from compression of the urethra by hypertrophied prostate tissue. They may be irritative (urgency, frequency, nocturia), obstructive (decreased stream, incomplete emptying, straining), or both, and are seen in more than one-third of men by age 65 yrs. The affected gland may be normal in size, or may feel symmetrically enlarged, smooth, and firm, though slightly elastic; there may be obliteration of the median sulcus and more notable protrusion into the rectal lumen. Because of the limited nature of the digital rectal examination, the severity of symptoms may not correlate with the examination findings.

Prostate Cancer



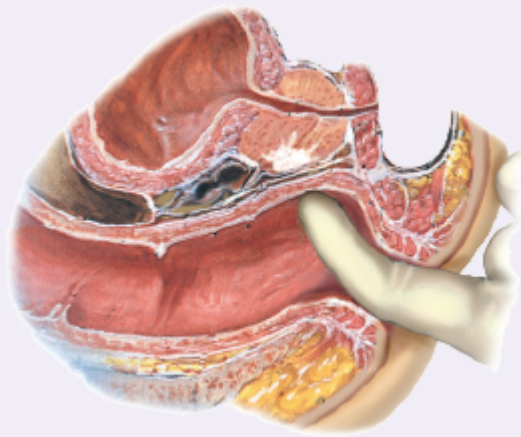

Prostate cancer is suggested by an area of hardness in the gland, such as a distinct hard nodule or firmness. As the cancer enlarges, it feels irregular and may extend beyond the confines of the gland. The median sulcus may be obscured. Hard areas in the prostate are not always malignant. They may also result from prostatic stones, chronic inflammation, and other conditions.

REFERENCES

1. McVary KT. BPH: epidemiology and comorbidities. *Am J Manag Care*. 2006;12(5 Suppl):S122–S128.
2. Barry MJ, Fowler FJ Jr, O’Leary MP, et al. The American Urological Association symptom index for benign prostatic hyperplasia. The Measurement Committee of the American Urological Association. *J Urol*. 1992;148(5):1549–1557; discussion 1564.
3. Siegel RL, Miller KD, Jemal A. Cancer statistics, 2018. *CA Cancer J Clin*. 2018;68(1):7–30.
4. Howlader N, Noone AM, Krapcho M, eds., et al. SEER Cancer Statistics Review, 1975–2014, National Cancer Institute. Bethesda, MD, 2017. Available at https://seer.cancer.gov/csr/1975_2014/.

5. National Cancer Institute. Available at <https://www.cancer.gov/types/prostate/hp/prostate-genetics-pdq>. Accessed June 3, 2018.
6. National Cancer Institute. Available at https://www.cancer.gov/types/prostate/hp/prostate-prevention-pdq#section/_17. Accessed June 3, 2018.
7. Lippman SM, Klein EA, Goodman PJ, et al. Effect of selenium and vitamin E on risk of prostate cancer and other cancers: the Selenium and Vitamin E Cancer Prevention Trial (SELECT). *JAMA*. 2009;301(1):39–51.
8. Thompson IM, Goodman PJ, Tangen CM, et al. The influence of finasteride on the development of prostate cancer. *N Engl J Med*. 2003;349(3):215–224.
9. Andriole GL, Bostwick DG, Brawley OW, et al. Effect of dutasteride on the risk of prostate cancer. *N Engl J Med*. 2010;362(13):1192–1202.
10. Theoret MR, Ning YM, Zhang JJ, et al. The risks and benefits of 5alpha-reductase inhibitors for prostate-cancer prevention. *N Engl J Med*. 2011;365(2):97–99.
11. Cooperberg MR, Carroll PR. Trends in Management for Patients With Localized Prostate Cancer, 1990–2013. *JAMA*. 2015;314(1):80–82.
12. Schroder FH, Hugosson J, Roobol MJ, et al. Screening and prostate-cancer mortality in a randomized European study. *N Engl J Med*. 2009;360(13):1320–1328.
13. Andriole GL, Crawford ED, Grubb RL 3rd, et al. Mortality results from a randomized prostate-cancer screening trial. *N Engl J Med*. 2009;360(13):1310–1319.
14. Schroder FH, Hugosson J, Roobol MJ, et al. Screening and prostate cancer mortality: results of the European Randomised Study of Screening for Prostate Cancer (ERSPC) at 13 years of follow-up. *Lancet*. 2014;384(9959):2027–2035.
15. Pinsky PF, Prorok PC, Yu K, et al. Extended mortality results for prostate cancer screening in the PLCO trial with median follow-up of 15 years. *Cancer*. 2017;123(4):592–599.
16. US Preventive Services Task Force, Grossman DC, Curry SJ, et al. Screening for Prostate Cancer: US Preventive Services Task Force Recommendation Statement. *JAMA*. 2018;319(18):1901–1913.
17. Wolf AM, Wender RC, Etzioni RB, et al. American Cancer Society guideline for the early detection of prostate cancer: update 2010. *CA Cancer J Clin*. 2010;60(2):70–98.
18. Carter HB, Albertsen PC, Barry MJ, et al. Early detection of prostate cancer: AUA Guideline. *J Urol*. 2013;190(2):419–426.
19. Stacey D, Legare F, Lewis K, et al. Decision aids for people facing health treatment or screening decisions. *Cochrane Database Syst Rev*. 2017;4:CD001431.
20. Madsen FA, Bruskewitz RC. Clinical manifestations of benign prostatic hyperplasia. *Urol Clin North Am*. 1995;22(2):291–298.

CHAPTER 23

Musculoskeletal System

The Bates' suite offers these additional resources to enhance learning and facilitate understanding of this chapter:

- *Bates' Pocket Guide to Physical Examination and History Taking*, 9th edition
- *Bates' Visual Guide to Physical Examination* (Vol. 16: Musculoskeletal System)
- thePoint online resources, for students and instructors:
<http://thepoint.lww.com>

ANATOMY AND PHYSIOLOGY

Joints

To evaluate joint function, it is important to be familiar with the types of joints and how they articulate, or interconnect, and the role of bursae in easing joint movement (Box 23-1). Synovial, cartilaginous, and fibrous joints are the three primary types of joint articulation and each allows varying degrees of movement.

Box 23-1. Types of Joints

Type of Joint	Extent of Movement	Examples
Synovial	Freely movable	Knee, shoulder
Cartilaginous	Slightly movable	Vertebral bodies of the spine, symphysis pubis, sternomanubrial joint

Synovial Joints. The bones of these joints do not touch each other, and the joint articulations are *freely movable* within the limits of the surrounding ligaments (Fig. 23-1). The bones are covered by *articular cartilage*, which is composed of a collagen matrix containing charged ions and water that allows it to change shape in response to pressure or load, and separated by a *synovial cavity* that cushions joint movement. A *synovial membrane* lines the synovial cavity and secretes a small amount of viscous lubricating fluid called *synovial fluid*. This fluid also provides nutrition to the adjacent relatively avascular articular cartilage. The membrane pouches out at the edges before attaching at the margins of the articular cartilage to accommodate joint movement. Surrounding the joint is a fibrous *joint capsule*, which is strengthened by and in some cases continuous with ligaments extending from bone to bone.

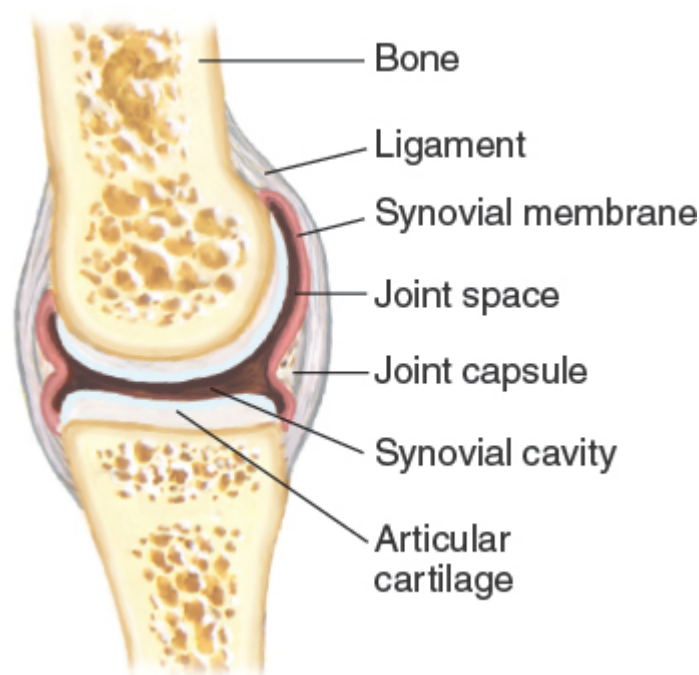

FIGURE 23-1. Synovial joint.

Many of the joints we examine are *synovial*, or movable, *joints* (Box 23-2). The shape of the articulating surfaces of synovial joints, as well as the surrounding soft tissues, determines the direction and extent of joint motion. Younger people and women tend to have increased soft tissue laxity, leading

to increased range of motion (“double-jointed”). As you learn to examine the musculoskeletal system, focus on relating the anatomy of the joint to its movement. Knowing the underlying joint anatomy and allowable movement will help you assess possible diagnoses, especially degenerative disorders or possible trauma.

Box 23-2. Types of Synovial Joints

Type of Synovial Joint	Articular Shape	Movement	Examples
Spheroidal (ball and socket)	Convex surface in concave cavity	Wide-ranging—flexion, extension, abduction, adduction, rotation, circumduction	Shoulder, hip
Hinge	Flat, planar	Motion in one plane; flexion, extension	Interphalangeal joints of hand and foot; elbow
Condylar	Convex or concave	Movement of two articulating surfaces not dissociable	Knee; temporomandibular joint

Spheroidal Joints. Spheroidal joints have a ball-and-socket configuration—a rounded, convex surface articulating with a concave cuplike cavity, allowing a wide range of rotatory movement, as in the shoulder and hip (Fig. 23-2).



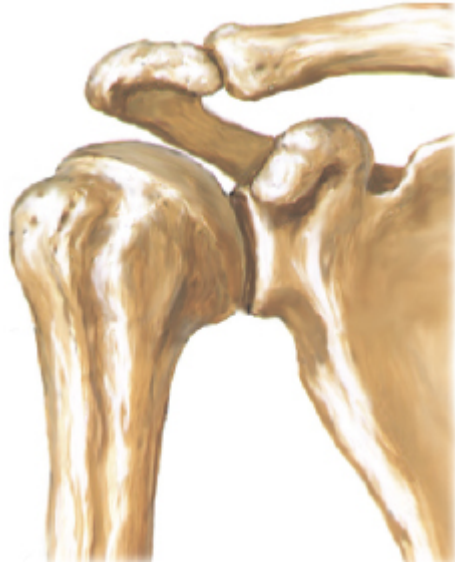

FIGURE 23-2. Spheroidal joint (ball and socket).

Hinge Joints. Hinge joints are flat, planar, or slightly curved, allowing only a gliding motion in a single plane, as in flexion and extension of the elbow (Fig. 23-3).



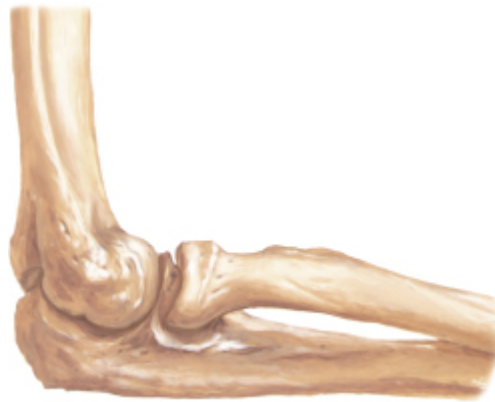

FIGURE 23-3. Hinge joint.

Condylar Joints. Condylar joints, such as the wrist joint, have articulating surfaces that are convex or concave (Fig. 23-4). These joints allow flexion, extension, rotation, and motion in the coronal plane.



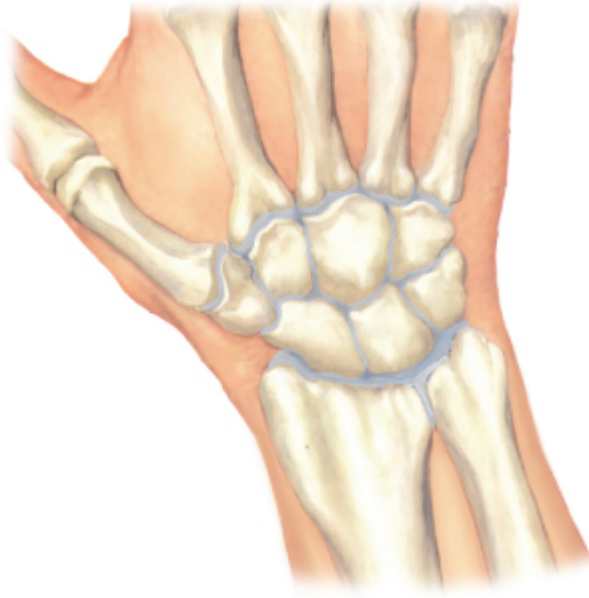

FIGURE 23-4. Condylar joints.

Cartilaginous Joints. Fibrocartilaginous discs separate the bony surfaces of these joints, which allow for a small amount of movement (Fig. 23-5). Examples include the intervertebral joints, the symphysis pubis, and the sternomanubrial joint. The surfaces of the bones on either side of the joint are covered with hyaline cartilage. The fibrocartilage at these joints is compressible and may assist with absorbing shock across a joint. An example is the *nucleus pulposus* at the center of each intervertebral disc that helps both with movement of the spine in all planes and acts to cushion shock through the spine.

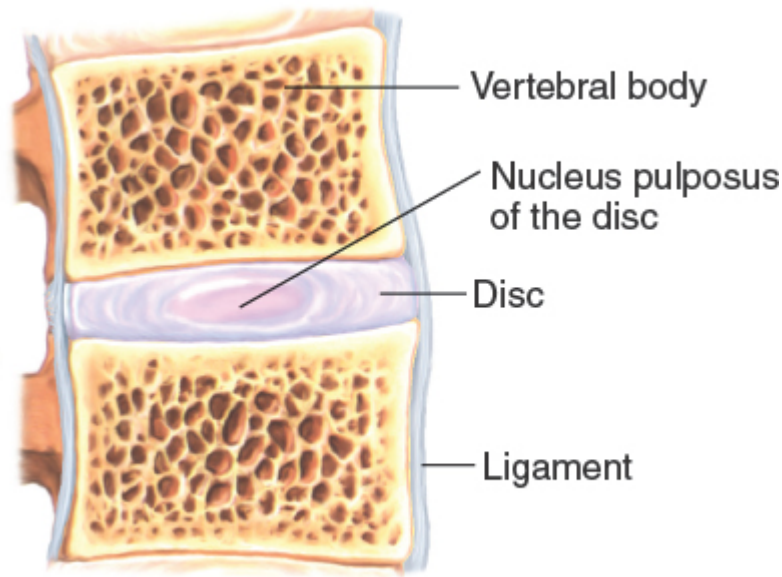

FIGURE 23-5. Cartilaginous joint.

Fibrous Joints. Fibrous joints, such as the sutures of the skull, have intervening layers of fibrous tissue or cartilage that hold the bones together (Fig. 23-6). The bones are almost in direct contact, which allows *no appreciable movement*.



FIGURE 23-6. Fibrous joint.

Bursae

Bursae are roughly disc-shaped synovial sacs that facilitate joint action and allow adjacent muscles or muscles and tendons to glide over each other during movement with reduced friction. They can lie between the skin and the convex surface of a bone or joint, as in the prepatellar bursa of the knee (p. 803) or in areas where tendons or muscles rub against bone, ligaments, or other muscles and tendons, as in the subacromial bursa of the shoulder (pp. 763–764).

Your knowledge of the soft tissue structures, ligaments, tendons, and bursae will help you evaluate inflammatory disorders, traumatic injuries, and overuse syndromes.

Articular and Extraarticular Joint Structures

The joints and their related anatomic elements are often grouped into articular or extraarticular structures to guide thinking about diagnostic possibilities. *Articular structures* include the joint capsule and articular cartilage, the synovium and synovial fluid, intraarticular ligaments, and juxtaarticular bone. *Extraarticular structures* include periarticular **ligaments** (rope-like bundles of collagen fibers that connect bone to bone), **tendons** (bundles of collagen fibers that connect muscle to bone), bursae, muscle, fascia, nonarticular bone, nerves, and overlying skin.

Pathology of articular structures typically involves swelling and tenderness of the joint, crepitus, instability, “locking,” or deformity and limits *both active and passive range of motion (ROM)* due to stiffness, mechanical blockage, or pain.¹

Pathology involving extraarticular structures rarely causes intraarticular joint swelling, instability, or joint deformity, typically involves “point or focal tenderness in regions adjacent to articular structures,” and limits *active ROM only*.¹

HEALTH HISTORY: GENERAL APPROACH

Despite the distinct differences in the structures of the musculoskeletal system, joints share similar foundational components.² All of these structures—bone, ligaments, cartilage, synovium, surrounding tendons and muscles, associated bursae, blood vessels, nerves, fat, and skin—may be injured by compression or stretching or seeded by infection or cancer. A careful history should elicit characteristic features of injury to each of these musculoskeletal structures.

Also, evaluating a musculoskeletal complaint requires a firm understanding of anatomy and how these anatomical structures relate and work with each

other. Learn to visualize the joint's underlying anatomy. Visualization helps trigger the health interview questions you will ask and the examination techniques and maneuvers you will need to perform next to confirm what you are thinking as diagnostic possibilities.

Age may also provide clues to causes of joint pain.¹ If *age <60 years*, consider repetitive strain or overuse syndromes, crystal-induced arthritis, rheumatoid arthritis (RA), psoriatic arthritis, reactive arthritis, and infectious arthritis. If *age >60 years*, look for osteoarthritis (OA), gout and pseudogout, polymyalgia rheumatica (PMR), osteoporotic fracture, and septic bacterial arthritis.

Common or Concerning Symptoms

- Joint pain
- Neck pain
- Low back pain

Joint Pain

Joint pain is a leading complaint of patients seeking health care. Begin by asking, “Do you have any joint pain?” [Ask the patient to point to the pain.](#) As you elicit the patient's story, you must diligently clarify the attributes of each symptom, including context, associations, and chronology. For pain and many other symptoms, understanding these essential characteristics, summarized as the seven attributes of a symptom, is critical ([Box 23-3](#)).

Generalized muscle “aches and pains” are called **myalgias**. **Arthralgia** is a joint pain without evidence of arthritis.

See [Chapter 3](#), Health History, for the seven features of pain, pp. 45–47.

Box 23-3. Tips for Assessing Joint Pain

- Ask the patient to “*point to the pain*,” ideally with one finger if possible. This may save considerable time because many patients have trouble pinpointing pain location in words.
- Clarify and record when the pain started and the exact mechanism of injury to the best of the patient’s memory, particularly if there is a history of trauma.
- Determine whether the pain is *articular* or *extraarticular*, *acute* (usually days to weeks) or *chronic* (usually months to years), *inflammatory* or *noninflammatory*, and *localized* (*monoarticular*) or *diffuse* (*polyarticular*).
- Clarify the attributes of each symptom, including context, associations, and chronology.
- Characterizing the pain using the seven attributes of a symptom is critical: *location*, *quality*, *quantity or severity*, *timing*, *onset*, *remitting or exacerbating factors*, and *associated manifestations*.

Location. Ask the patient which joints are painful. Ask the patient to point to the pain, ideally with one finger if possible. If pain is localized to only one joint, it is **monoarticular**. Joint pain may also involve two to four joints (**oligoarticular** or **pauciarticular**) or more than four (**polyarticular**). Often, the size and kind of joints involved provide major diagnostic clues.

Pain in a single joint suggests injury; monoarticular arthritis; or extraarticular causes like tendinitis, bursitis, or soft tissues injury.

Oligoarticular (pauciarticular) arthritis can result from infection (e.g., gonorrhea or rheumatic fever, connective tissue disease, and OA) among other causes.

Causes of polyarthritis include viral or inflammatory from RA, systemic lupus erythematosus (SLE), or psoriasis.³

Spondyloarthropathies (e.g., psoriatic arthritis) often involve the spine, including sacroiliac joints and medium-to-large joints, such as the shoulders, hips, knees, and ankles. Smaller joint involvement, such as the wrists, fingers, and toes, is more consistent with RA and SLE.

If polyarticular, determine if there is a *pattern of involvement*. Does the pain migrate from joint to joint or steadily spread from one joint to multiple joints? Is the involvement *symmetric* (affecting similar joints on both sides of the body) or *asymmetric* (affecting different joints on different sides)? Is it *intermittent* or *constant* (fluctuating from mild, moderate, and/or severe)?

Rheumatic fever and gonococcal arthritis exhibit a migratory pattern of spread. In RA, the pattern is additive and progressive with symmetric involvement. Involvement is usually *asymmetric* in psoriatic, reactive, and inflammatory bowel disease (IBD)-associated arthritis.

Does it *radiate* or travel anywhere else? Pain originating in the small joints of the hands and feet is often more sharply localized than pain in larger joints.

Pain from the hip joint can be particularly deceptive since true pain from the hip joint typically radiates to the groin, although it can also cause knee pain. Sacral/sacroiliac pain is often in the buttock, and trochanteric pain from bursitis or tendinitis can occur on the lateral thigh.

Quality. What is the pain like? Ask, “Can you describe the pain (what it feels like)?” Patients may describe the pain in many different ways including dull, gnawing, or stiff. Because of the complex nature of joint anatomy, pain quality does not often designate specific diagnostic possibilities compared to the other symptom attributes, such as onset/timing and location/pattern of involvement.⁴

Severity. How bad is the pain? Ask for the severity rating on a scale of 1 to 10. In general, inflammatory causes of joint pain are considerably more painful than noninflammatory types. Different mechanisms appear to be involved—interleukins and tumor necrosis factor in inflammatory joint pain and prostaglandins, chemokines, and growth factors in noninflammatory pain.³

Inflammatory disorders have many causes¹: infectious (e.g., *Neisseria gonorrhoeae* or *Mycobacterium tuberculosis*), crystal-induced (gout, pseudogout), immune-related (RA, SLE), reactive (rheumatic fever, reactive arthritis), or idiopathic.

In noninflammatory disorders, consider trauma (e.g., rotator cuff tear in the shoulder), overuse (bursitis, tendinitis), degenerative changes (OA), or fibromyalgia.

Onset and Timing. Onset is especially important. When did (does) the pain start? How long does it last? How often does it come? How long has the pain been present? Has the pain progressed slowly or fluctuated with periods of improvement and worsening? Does it vary over the course of a day and in what way?

Did the pain or discomfort develop rapidly over the course of a few hours as the result of a specific event or insidiously over weeks to months without an obvious cause? *Acute joint pain typically lasts from days to weeks; chronic pain lasts for months to years.*

Severe pain of rapid onset in a red swollen joint occurs in acute septic arthritis or crystal-induced arthritis (gout; calcium pyrophosphate deposition disease [CPPD]).^{5,6} In children, consider osteomyelitis in a bone contiguous to a joint.

See Table 23-1, Patterns of Pain in and Around the Joints, pp. 824–825.

Also ask about the setting in which the pain occurs and how the pain arose. Include environmental factors, personal activities, emotional reactions, and other circumstances that may have contributed to the occurrence of the pain. Was there an acute injury or overuse from repetitive motion of the same part of the body? If the pain comes from trauma, determine in detail the *mechanism of injury* or the specific series of events that caused the joint pain.

Remitting or Exacerbating Factors. Ask what aggravates or relieves the pain. What are the effects of exercise or physical activity, rest, medications and physical therapy? You may want to quantify the change in severity, if any, using the same rating scale of 1 to 10 to describe it initially.

In inflammatory joint disorders (e.g., RA), rest tends to worsen the pain, whereas activity improves it. In mechanical joint disorders (e.g., OA), activity tends to increase the pain and stiffness, and rest improves the symptoms.

Associated Manifestations

Inflammation. Ask about the four cardinal features of inflammation—*swelling, warmth, and redness*, in addition to *pain*. Several of these features are best assessed on examination, but patients can often guide you to points of inflammation and pain. Ask the patient if anything else accompanies the pain. Also ask about fever or chills.

Inflammation with high-grade fever and chills is usually seen in septic arthritis. Low-grade fever can be present in crystal-induced arthritis or inflammatory arthritis like RA.

Extraarticular pain occurs in inflammation of bursae (**bursitis**), tendons (**tendinitis**), or tendon sheaths (**tenosynovitis**) as well as in *sprains* from stretching or tearing of ligaments.

Note that the symptoms of *decreased joint movement and stiffness* can help you decide if the pain might be *articular*.

Limitation in Movement and Stiffness. Musculoskeletal **stiffness** refers to a perceived tightness or resistance to movement. Elicit any pattern of stiffness if present. Is it worse in the morning but gradually better with activity? Or is there an intermittent “**gel phenomenon**,” namely brief periods of daytime stiffness following inactivity that usually last from 30 to 60 minutes then get worse again with movement?

Stiffness lasting more than 1 hour represents severe inflammation commonly seen in RA and PMR.

Morning stiffness that gradually improves with activity is more common in inflammatory disorders like RA and PMR.^{7–9} Intermittent stiffness or *gelling* that worsens over the course of the day is commonly seen in OA.¹⁰

To assess *decreased* or *limited movement*, ask about changes in activity due to problems with the involved joint, for example, in the ability to walk, stand, lean over, sit or sit up, rise from a sitting position, pinch, grasp, turn a page, or open a door handle or jar. Common activities like combing hair, brushing teeth, eating, dressing, and bathing may also be affected.

Articular joint pain generally involves decreased *active* (joint movement performed by the patient) *and passive* (joint

movement performed on the patient by the examiner) ROM with morning stiffness or “gelling.” Periarticular joint pain involves periarticular tenderness and pain with active ROM, while passive ROM remains intact.

Associated Constitutional Symptoms and Systemic Manifestations from Other Organ Systems. Some joint problems have associated *constitutional symptoms* such as fever, chills, rash, fatigue, anorexia, weight loss, and weakness. *Some joint disorders have systemic manifestations in other organ systems, which can provide important clues to diagnosis.* Watch for the symptoms, signs, and disorders associated with these disorders. Ask about any family history of joint or muscle disorders.

Constitutional symptoms are common in inflammatory arthritides such as RA, SLE, and PMR. High fever and chills suggest an infectious cause.

See Table 23-2, Systemic Manifestations of Musculoskeletal Disorders, p. 826.

Neck Pain

Neck pain is a common complaint, but it is essential to discern neck pain requiring immediate stabilization from pain resulting from the more common musculoskeletal causes. *If the patient reports neck trauma, from a motor vehicle accident, for example, ask about neck tenderness and consider clinical decision rules that identify risk of cervical spine injury.* Persistent pain after blunt trauma or a collision almost always warrants further evaluation.

See Table 23-3, Pains in the Neck, p. 827.

Neck pain is usually self-limited without the need for treatment, but it is important to ask about radiation into the arm or scapular area, arm weakness, numbness, or paresthesias that could indicate impingement of the spinal cord or one of the spinal nerves.¹¹

Radicular pain signals spinal nerve compression and/or irritation. Any level can be affected, but the C6 and C7 levels are most common. Unlike low back pain, foraminal impingement from

degenerative joint changes is more common (70% to 75%) than disc herniation (20% to 25%).¹²

Low Back Pain

At least 60% of adults have low back pain at least once during their lifetime with prevalence and related disability peaking between ages 35 and 55. Begin by asking, “Where is your back pain?.” Using open-ended questions, get a clear and complete picture of the problem, especially the location, radiation of the pain, specific exacerbating positions, and any prior history of trauma.

See Table 23-4, Low Back Pain, pp. 828–829.

Most guidelines categorize low back pain into three groups: nonspecific (>90%), nerve root entrapment with radiculopathy or spinal stenosis (~5%), and pain from a specific underlying disease (1% to 2%).^{13,14}

Nonspecific low back pain is usually from musculoligamentous injuries and age-related degenerative processes of the intervertebral discs and facet joints.

Note that the term “nonspecific low back pain” is preferred to “low back sprain or strain.”

Determine if the pain is *on the midline* (over the spinous processes of the vertebrae) or *off the midline* (in the paraspinal muscles surrounding the spine).

For *midline back pain*, diagnoses can include: musculoligamentous injury; disc herniation; degenerative disc disease; degenerative disease of the facet joints of the spine; vertebral fracture or collapse; and, rarely, spinal cord metastases or epidural abscess. For *pain off the midline*, assess for muscle strain, myofascial pain (trigger points), sacroiliitis, greater trochanteric pain syndrome, and hip arthritis as well as for renal conditions like pyelonephritis or stones.

Is there radiation into the buttock or lower extremity? Is there any associated numbness, paresthesia or weakness?

Sciatica is radicular gluteal and posterior leg pain usually caused by impingement nerve roots at the L4–S1 root levels (see p. 828 for related neurologic findings). Up to 85% of cases are associated with a disc disorder, usually at L4–L5 or L5–S1 levels.¹⁵ Pain associated with forward flexion of the spine, straight-leg raise or seated slump maneuvers, or Valsalva or sneezing is suggestive of underlying disc disease. Leg pain that improves with lumbar forward flexion occurs in spinal stenosis.

In addition to asking for any limitation in movement and stiffness, it is important that you ask about associated bladder or bowel dysfunction. Elicit any other associated manifestations that may be warning signs or red flags for serious underlying systemic disease ([Box 23-4](#)).¹⁴

Consider cauda equina syndrome from an S2–S4 midline disc herniation or tumor if there is bowel or bladder dysfunction (usually urinary retention with overflow incontinence), especially with saddle anesthesia or perineal numbness. Pursue immediate imaging and surgical evaluation.¹³

Box 23-4. Red Flags for Low Back Pain from Underlying Systemic Disease

- Age <20 yrs or >50 yrs
- History of cancer
- Unexplained weight loss, fever, or decline in general health
- Pain lasting more than 1 mo or not responding to treatment
- Pain at night or present at rest
- History of intravenous drug use, addiction, or immunosuppression
- Presence of active infection or human immunodeficiency virus (HIV) infection
- Long-term steroid therapy
- Saddle anesthesia
- Bladder or bowel incontinence
- Neurologic symptoms or progressive neurologic deficit
- Lower extremity weakness

PHYSICAL EXAMINATION: GENERAL APPROACH

During the interview, the patient has shared his or her ability to carry out normal activities of daily living. **Keep the patient's baseline level of function in mind as you perform the musculoskeletal examination.** During the general survey, you have assessed the patient's general appearance, body proportions, and ease of movement. Now visualize the underlying anatomy of the joints and recall pertinent elements of the history, for example, the mechanism of injury if there is trauma and the time course of symptoms and specific functional limitation. Recall that the anatomical shape of each joint determines its ROM.

The detail needed for examining joints varies widely. On a screening examination of a patient who has no musculoskeletal complaints, it is adequate to inspect and observe the trunk and extremities for any visible abnormalities. You may also want to perform a complete active ROM with each joint. However, in a patient with specific musculoskeletal complaints, it is important to do a thorough musculoskeletal examination to delineate the extent of these abnormalities.¹⁶

As you begin your examination, remind yourself to be systematic. The approach can be divided into three broad sections: visual inspection, palpation, and the evaluation of joint motion (Look, Feel and Move).¹⁷ This systematic approach can best be remembered by the mnemonic *IPROMS* (“*I promise...*”), which includes **Inspection, Palpation of bony structures and related joint and soft tissue structures, assessment of Range Of Motion, and Special maneuvers to test specific movements.**

1. **Inspect:** *Look*—evaluate visually for signs of deformity, swelling, scars, inflammation or muscle atrophy.
2. **Palpate:** *Feel*—use surface anatomy landmarks to localize points of tenderness or fluid collection.
3. **Range of Motion:** have the patient actively move the involved joints, then move them passively as the examiner.

4. Special Maneuvers: *Move*—perform stress maneuvers (if indicated) to evaluate joint stability and the integrity of ligaments, tendons, and bursae, especially if pain or trauma is present.

In addition, assess any areas of inflammation, especially tenderness, swelling, warmth, and redness, and, whenever possible, evaluate the neurologic and vascular integrity of the area by checking sensation, strength, and pulses.

Inspection

During inspection, *look* for **joint symmetry** of involvement. Is the change in joints on both sides of the body, or is the change only in one or two joints?

Acute involvement of only one joint suggests trauma, septic arthritis, or crystal-induced arthritis. RA is typically polyarticular and symmetrical.^{8,18–20}

Note any *deformities* or *malalignment of bones or joints*.

Malalignment can occur in Dupuytren contracture (p. 834), bow-legs (*genu varum*), or knock-knees (*genu valgum*), for example.

Use inspection to assess the *surrounding tissues*, noting skin changes, subcutaneous nodules, muscle atrophy, and location of tenderness if present.

Palpation

Use palpation to *feel* not only the musculoskeletal structures affected but also key anatomic landmarks nearby. This will help orient you as you try to visualize the underlying anatomy of the joints. This is particularly helpful when movement is limited since the anatomic shape of joints determine their ROM.

Also note any **crepitus**, an audible or palpable crunching during movement of tendons or ligaments over bone or areas of cartilage loss. It may occur in joints without pain and is more significant when associated with symptoms or signs.

Look for subcutaneous nodules in RA or rheumatic fever, effusion in trauma, and crepitus over inflamed joints in OA or over the inflamed tendon sheaths of tenosynovitis.

Also inspect and palpate any joints with signs of *inflammation* (Box 23-5).

Box 23-5. Assessing the Four Signs of Inflammation

- **Swelling.** Palpable swelling may involve: (1) the synovial membrane, which can feel boggy or doughy; (2) **effusion** from excess synovial fluid within the joint space; or (3) soft tissue structures, such as bursae, tendons, and tendon sheaths.
- **Warmth.** Use the backs of your fingers to compare the involved joint with its unaffected contralateral joint or with nearby tissues if both joints are involved.
- **Redness.** Redness of the overlying skin is the least common sign of inflammation near the joints and is usually seen in more superficial joints like fingers, toes, and knees.
- **Pain or tenderness.** Try to identify the specific anatomic structure that is tender.

Palpable bogginess or doughiness of the synovial membrane indicates synovitis, which is often accompanied by effusion. Palpable joint fluid is present in effusion. Tenderness over the tendon sheath is seen in tendinitis.

Increased warmth can be seen in arthritis, tendinitis, bursitis, and osteomyelitis.

Diffuse tenderness and warmth over a thickened synovium suggest arthritis or infection; focal tenderness suggests injury and trauma.

Redness over a tender joint suggests acute inflammation of the joint or synovium, like in septic, crystal-induced, or rheumatoid arthritis.

Range of Motion

There are two phases of **range of motion**: **active** (by the patient) and **passive** (by the examiner).

If patients have painful joints, *move* them gently or let patients demonstrate the movements themselves, showing you how they manage.

For injured joints with concern for fracture, consider an x-ray before attempting movement.

Test active and passive ROM and maneuvers to demonstrate *limitations in ROM* or *joint instability* from excess mobility of joint ligaments, called **ligamentous laxity**.

Decreased ROM is present in arthritis, joints with effusion, joints with tissue inflammation or surrounding fibrosis, or bony fixation (*ankylosis*).

Special Maneuvers

Certain special maneuvers or motions are performed during the musculoskeletal examination to evaluate underlying mechanisms of a patient's symptom, often pain, or an underlying structural abnormality such as a joint laxity or weakness. Again, a sound understanding of the anatomic structures is crucial. If you are performing a maneuver designed to reproduce pain, warn the patient beforehand and perform it with care. As you carefully perform the maneuver and the symptom is reproduced or the structural finding is observed, picture how the underlying structures contribute to what the patient is experiencing or what you are observing.

The special maneuvers of specific joints that can help identify common pathologic conditions will be described in the related sections to follow.

Other Examination Techniques

Finally, test *muscle strength* to aid in the assessment of joint function and ensure normal *sensation* and good *distal pulses*.

For these techniques, see Chapter 24, Nervous System, pp. 860–862, and Chapter 17, Peripheral Vascular System, pp. 574–578.

REGIONAL JOINT EXAMINATIONS

The following sections follow a head-to-toe sequence, beginning with the jaw and joints of the upper extremities and ending with the ankles and feet. Each section will include an overview of distinguishing anatomical and functional characteristics of the joint and examination techniques specific to that joint (IPROMS)—inspection, palpation of bony and soft tissue structures, ROM (the arc of measurable joint movement in a single plane), and special maneuvers for testing joint function and stability.

Temporomandibular Joint

The temporomandibular joint (TMJ) is the most active joint in the body, opening and closing up to 2,000 times a day (Figs. 23-7 and 23-8). It is formed by the fossa and articular tubercle of the temporal bone and the condyle of the mandible. It lies midway between the external acoustic meatus and the zygomatic arch.

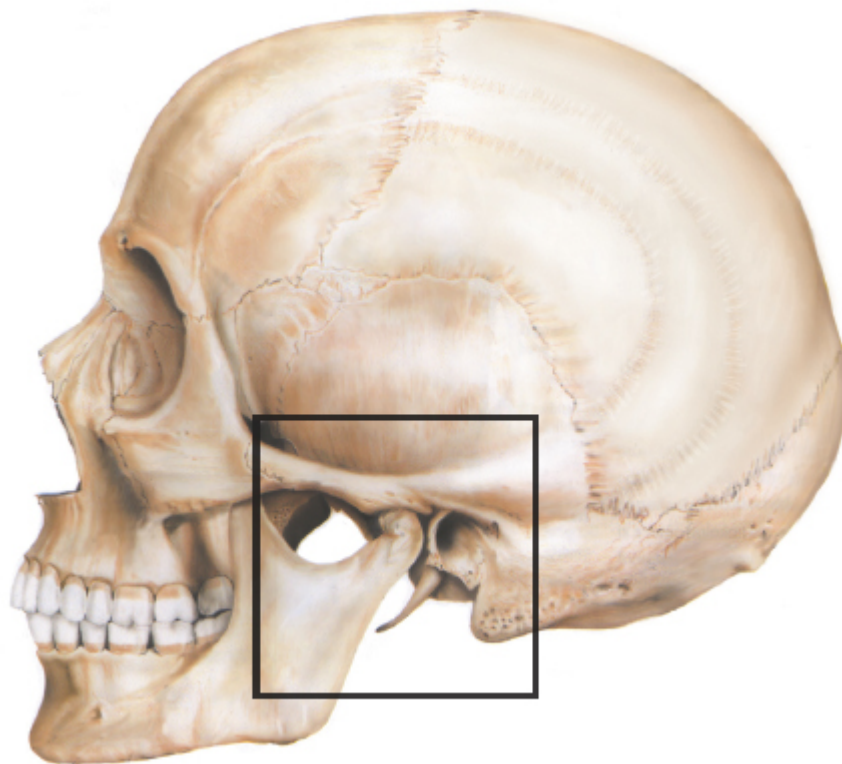

FIGURE 23-7. Area of temporomandibular joint in adult skull.

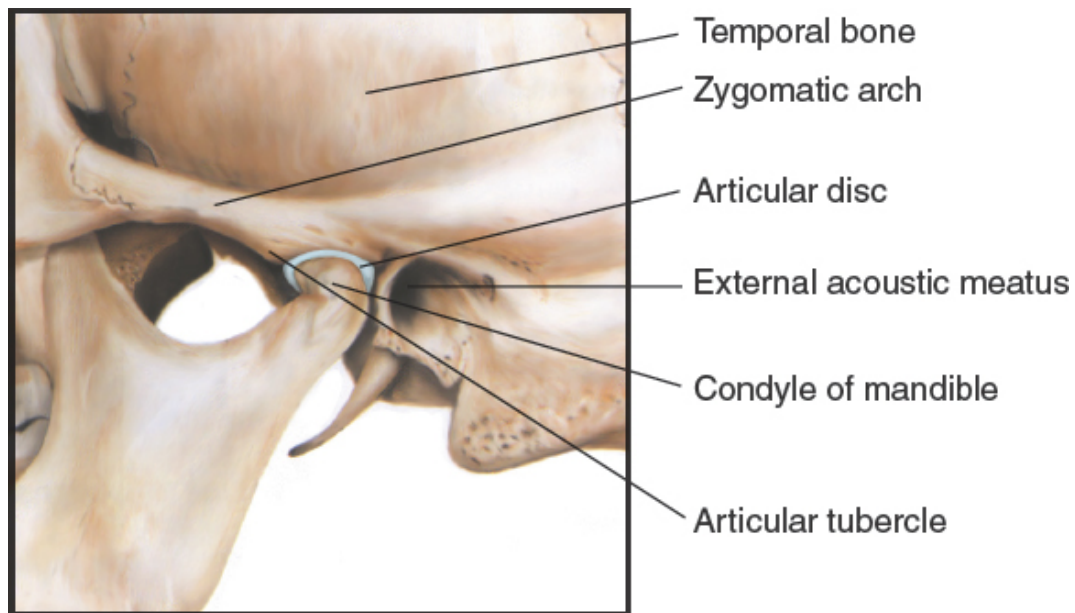

FIGURE 23-8. Temporomandibular joint, inset.

A fibrocartilaginous disc cushions the action of the condyle of the mandible against the synovial membrane and capsule of the articulating surfaces of the temporal bone. Therefore, it is a *condylar synovial joint*. The principal muscles opening the mouth are the *external pterygoids* (Fig. 23-9). Closing the mouth are the muscles innervated by cranial nerve V, the trigeminal nerve, including the *masseter*, the *temporalis*, and the *internal pterygoids* (see p. 759).

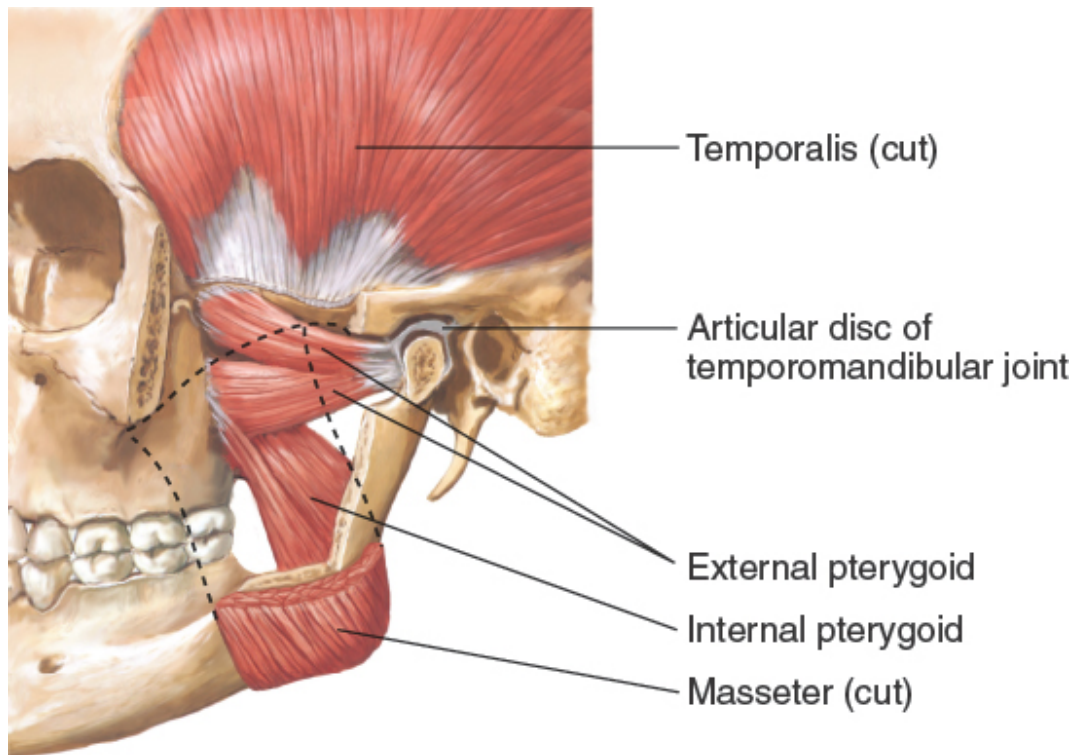

FIGURE 23-9. TMJ muscles.

Techniques of Examination

Key Components of the Temporomandibular Joint Examination

- Inspect the face and TMJ (swelling, redness).
- Palpate muscles of mastication (masseters, temporal muscles, pterygoid muscles).
- Assess range of motion: opening and closing; protrusion and retraction; and lateral, or side-to-side, motions.

Inspection. Inspect the face for symmetry. Inspect the TMJ for swelling or redness. Swelling may appear as a rounded bulge just anterior to the external auditory meatus.

Facial asymmetry is often seen in TMJ disorders. These disorders can have many etiologies. Typically, there is unilateral

chronic pain with chewing, jaw clenching, or teeth grinding often accompanied by headache.^{21,22} Pain with chewing can also occur in trigeminal neuralgia and temporal arteritis.

Palpation. To locate and palpate the joint, place the tips of your index fingers just in front of the tragus of each ear and ask the patient to open his or her mouth (Fig. 23-10). The fingertips should drop into the joint spaces as the mouth opens. Note any swelling or tenderness. Snapping or clicking may be felt or heard in normal people and is not necessarily a sign of pathology.

Palpable crepitus or clicking is present in poor occlusion, meniscus injury, or synovial swelling from trauma.



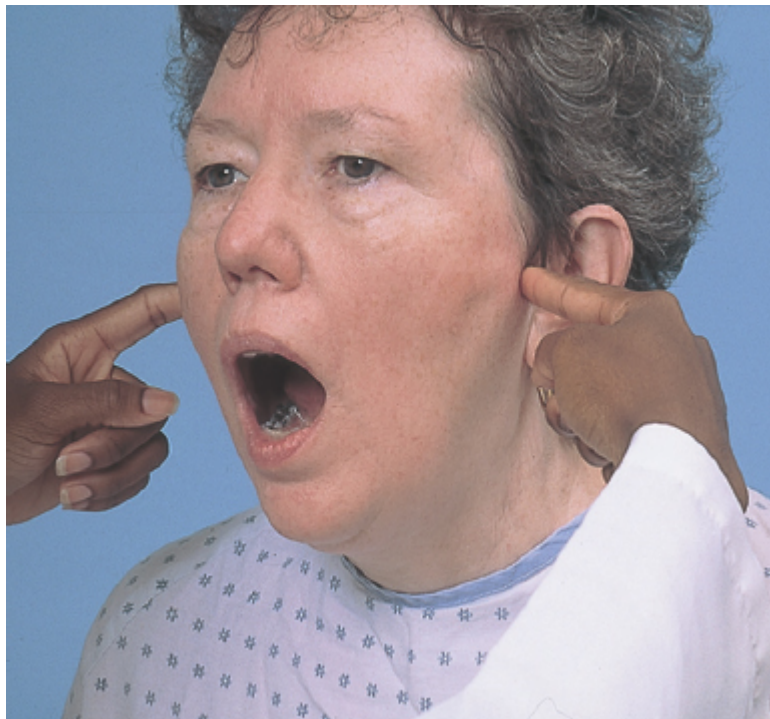

FIGURE 23-10. Palpating the TMJ while asking the patient to open and close mouth.

Palpate the *muscles of mastication* (see Fig. 23-9):

In TMJ syndrome, there is pain and tenderness with palpation.

- *Masseters*, externally at the angle of the mandible
- *Temporal muscles*, externally during clenching and relaxation of the jaw

- *Pterygoid muscles*, internally between the tonsillar pillars at the mandible (difficult to palpate)

Range of Motion. The TMJ has glide and hinge motions in its upper and lower portions, respectively. Grinding or chewing consists primarily of gliding movements in the upper compartments.

ROM is threefold: ask the patient to demonstrate *opening* and *closing*; *protrusion* and *retraction* (by jutting the mandible forward); and *lateral*, or *side-to-side*, motion (Box 23-6). Normally, as the mouth is opened wide, three fingers can be inserted between the incisors. During normal protrusion of the jaw, the bottom teeth can be placed in front of the upper teeth.

Box 23-6. Range of Motion of the Temporomandibular Joint

Jaw Movement	Primary Movement	Muscles Affecting	Patient Instructions
Opening	Inferior head of lateral pterygoid, anterior digastric, mylohyoid		“Open your mouth wide.” Swelling, tenderness, and decreased ROM signal TMJ inflammation or arthritis.
Closing	Masseter, anterior and middle temporalis, medial pterygoid, superior head lateral pterygoid		“Close your mouth.”
Protrusion	Lateral pterygoid		“Move your lower jaw by sticking it out (jutting it out).”
Retraction (Retrusion)	Middle and posterior temporalis		“Move your lower jaw by moving it in toward you.”
Side-to-side (Laterotrusion)	Ipsilateral middle and posterior temporalis, contralateral inferior head lateral pterygoid		“Move your lower jaw from side to side.”

Patients who are unable to close their mouths may have dislocated the TMJ, which can happen with extreme mouth opening. More uncommonly, TMJ dislocation can be caused by trauma.

Shoulder Joint

The shoulder derives its mobility from a complex interconnected structure of three joints; three large bones; and three principal muscle groups, often referred to as the *shoulder girdle*. These structures are viewed as **dynamic stabilizers**, which are capable of movement, or **static stabilizers**, which are incapable of movement ([Box 23-7](#)).

Box 23-7. Shoulder Girdle Stabilizers

- **Dynamic stabilizers:** These consist primarily of the *SITS muscles of the rotator cuff* (**S**upraspinatus, **I**nfra-spinatus, **T**eres minor, and **S**ubscapularis), which move the humerus and compress and stabilize the humeral head within the glenoid cavity. Other muscles, such as the biceps brachii, the latissimus dorsi, and pectoralis major also play a role in stabilizing the shoulder.
- **Static stabilizers:** These are the bony and ligamentous structures of the shoulder girdle including the labrum, the articular capsule, and the glenohumeral ligaments. The *labrum* is a fibrocartilaginous ring that surrounds the glenoid and deepens its socket, providing greater stability to the humeral head. The rotator cuff and glenohumeral ligaments strengthen the joint capsule and add to joint stability.

The bony structures of the shoulder include the humerus, the clavicle, and the scapula ([Fig. 23-11](#)). The scapula is anchored to the axial skeleton only by the sternoclavicular joint and inserting muscles, often called the *scapulothoracic articulation* because the sternoclavicular joint is not a true joint.

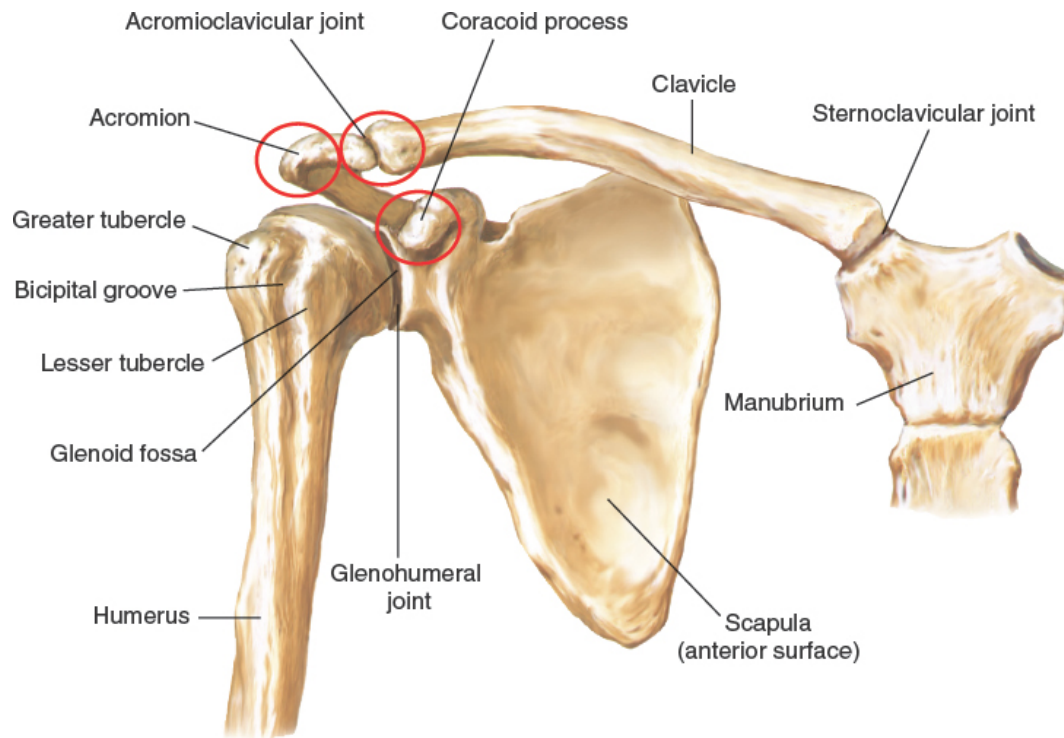

FIGURE 23-11. Anatomy of the right shoulder.

Identify the *manubrium*, the *sternoclavicular joint*, and the *clavicle*. Also identify the *tip of the acromion*, the *greater tubercle of the humerus*, and the *coracoid process*, which are important landmarks of shoulder anatomy.

Three different joints articulate at the shoulder:

- *Glenohumeral joint.* In this joint, the head of the humerus articulates with the shallow glenoid fossa of the scapula. This joint is deeply situated and normally not palpable. It is a ball-and-socket joint, allowing the arm its wide arc of movement.
- *Sternoclavicular joint.* The convex medial end of the clavicle articulates with the concave hollow in the upper sternum.
- *Acromioclavicular joint.* The lateral end of the clavicle articulates with the acromion process of the scapula.

Three groups of muscles attach at the shoulder:

Rotator cuff disorders are the most common cause of shoulder pain in primary care.

- The *scapulohumeral group* (Fig. 23-12) extends from the scapula to the humerus and includes the muscles inserting directly on the humerus, namely the *SITS muscles* of the rotator cuff:
 - *Supraspinatus*—originates on the posterior scapula superior to the scapular spine and runs above the glenohumeral joint; inserts on the greater tubercle
 - *Infraspinatus* and *Teres minor*—originate on the posterior scapula inferior to the scapular spine and cross the glenohumeral joint posteriorly; insert on the greater tubercle
 - *Subscapularis* (Fig. 23-13)—originates on the anterior surface of the scapula and crosses the joint anteriorly; inserts on the lesser tubercle

Axioscapular group

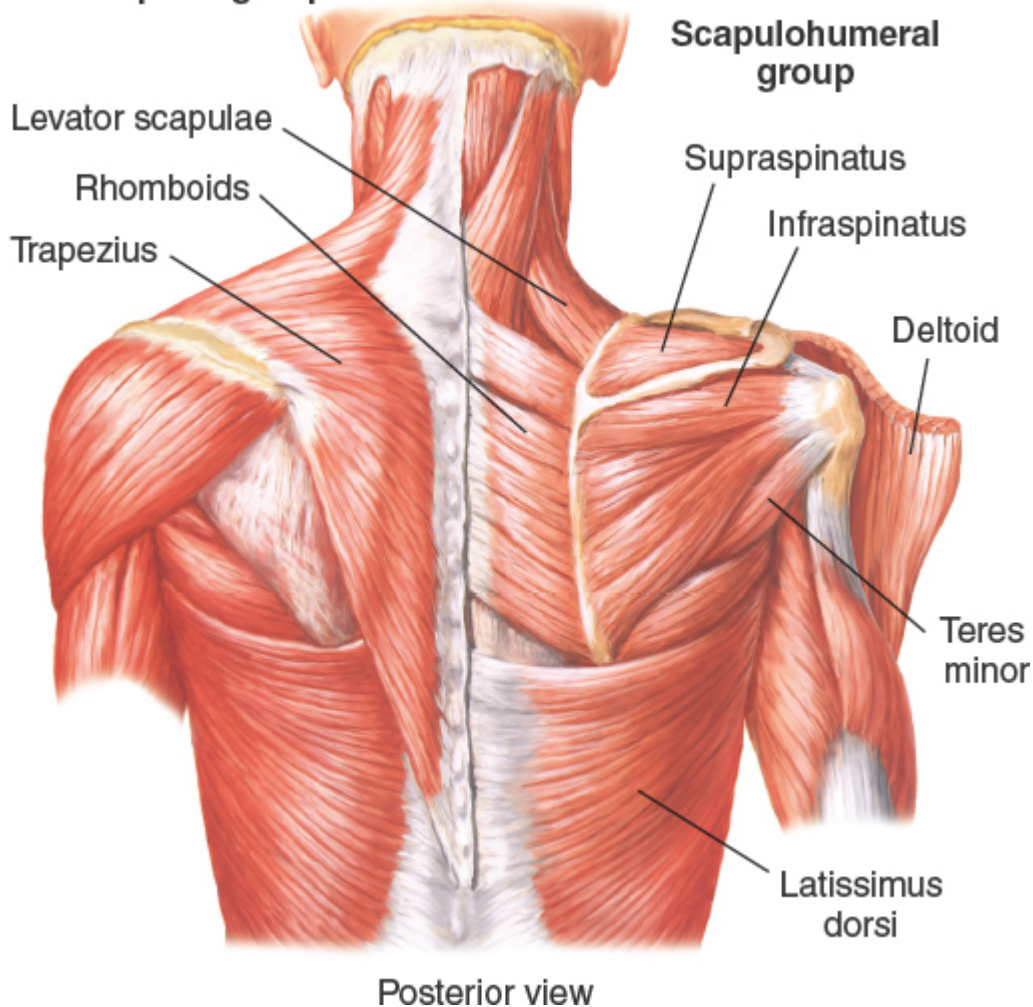

FIGURE 23-12. Axioscapular and scapulohumeral muscle groups.

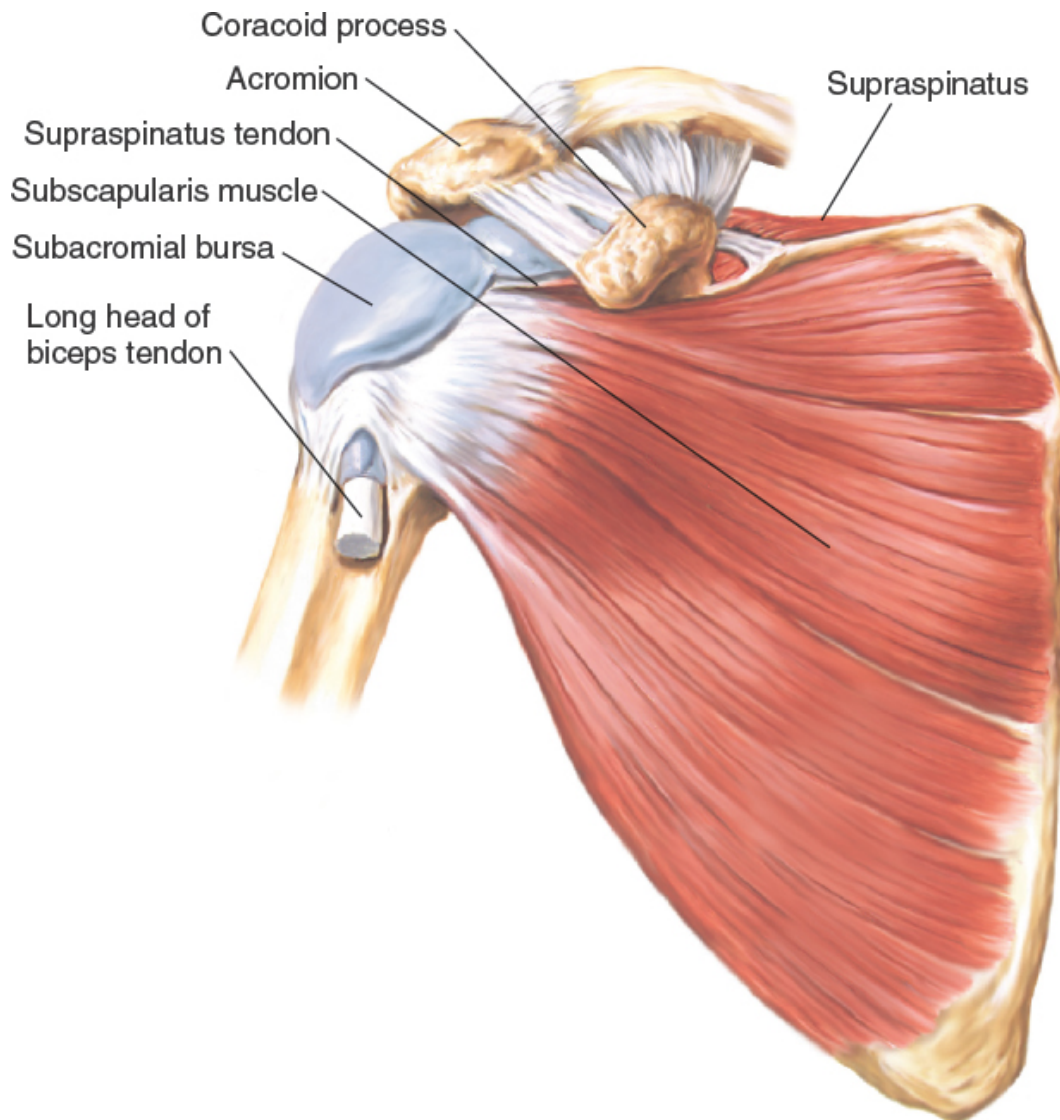

FIGURE 23-13. Anterior view of the right shoulder.

The scapulohumeral group abducts, internally and externally rotates the shoulder (hence the name *rotator cuff*) and depresses and rotates the head of the humerus (see [Fig. 23-12](#)).

- The *axioscapular group* attaches the scapula to the trunk and includes the trapezius, rhomboids, serratus anterior, and levator scapulae (see [Fig. 23-12](#)). These muscles rotate the scapula and pull the shoulder posteriorly.
- The *axiohumeral group* attaches the humerus to the trunk and includes the pectoralis major and minor and the latissimus dorsi ([Fig. 23-14](#)). These muscles rotate the shoulder internally and adduct the humerus.

The *biceps* and *triceps*, which connect the scapula to the bones of the forearm across the humerus, are also involved in shoulder movement, especially forward flexion (biceps) and extension (triceps).

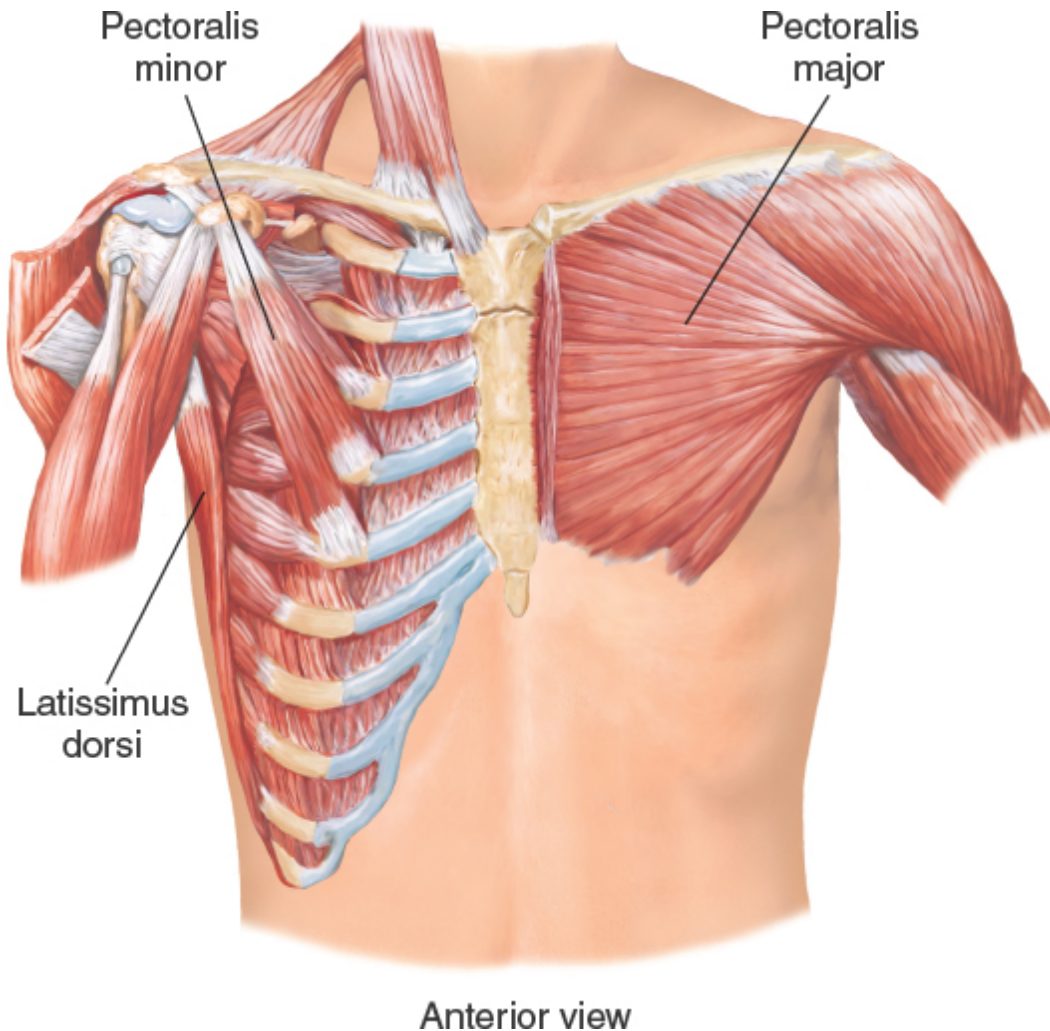

FIGURE 23-14. Axiohumeral muscle group.

Additional Structures. Surrounding the glenohumeral joint is a fibrous articular capsule formed by the tendon insertions of the rotator cuff and other capsular structures. The loose fit of the capsule allows the shoulder bones to separate and contributes to the shoulder's wide range of movement. The capsule is lined by a synovial membrane with two outpouchings—the *subscapular bursa* and the *synovial sheath of the tendon of the long head of the biceps*. The tendon of the long head of the biceps runs in the bicipital groove between the greater and lesser tubercles (see [Fig. 23-13](#)).

The principal bursa of the shoulder is the *subacromial subdeltoid bursa* and lies between the rotator cuff tendons and the acromion of the scapula, the acromioclavicular joint, the bicipital groove, and the deltoid muscle. Abduction of the shoulder compresses this bursa. Normally, the supraspinatus tendon and the subacromial subdeltoid bursa are not tender.

If the bursal surfaces are inflamed (*subacromial subdeltoid bursitis*), there may be tenderness just below the tip of the acromion, pain with abduction and rotation, and loss of smooth movement.

Techniques of Examination

Key Components of the Shoulder Joint Examination

- Inspect the shoulder and shoulder girdle anteriorly and the scapulae and related muscles posteriorly (swelling, deformity, atrophy, fasciculations, abnormal positioning).
- Palpate the sternoclavicular joint, clavicle, acromioclavicular joint, coracoid process, greater tubercle, biceps tendon, subacromial and subdeltoid bursae, and underlying palpable SITS muscles.
- Assess range of motion: flexion and extension, abduction and adduction, and internal and external rotations.
- Perform special maneuvers (if indicated): painful arc test, Neer test, Hawkins test, internal rotation lag test, external rotation lag test, drop arm test, external rotation resistance test, and empty can test.

Inspection. Inspect the shoulder and shoulder girdle anteriorly, then the scapulae and related muscles posteriorly.

Scoliosis may cause elevation of one shoulder. With anterior dislocation of the shoulder, the rounded lateral aspect of the shoulder appears flattened.²³

Note any swelling, deformity, muscle atrophy or **fasciculations** (fine tremors of the muscles), or abnormal positioning.

Atrophy of the supraspinatus and infraspinatus with increased prominence of scapular spine can appear within 2 to 3 weeks of a *rotator cuff tear*. Infraspinatus atrophy has been found to have a positive likelihood ratio (LR) of 2 for rotator cuff disease, making it an important finding if looking for a cuff tear.²⁴

Look for swelling of the joint capsule anteriorly or a bulge in the subacromial bursa under the deltoid muscle. Survey the entire upper extremity for color change, skin alteration, or unusual bony contours.

Swelling from synovial fluid accumulation is rare and must be significant before the glenohumeral joint capsule appears distended. Swelling in the acromioclavicular joint is easier to detect as the joint is more superficial.

When the shoulder muscles appear atrophic, inspect for scapular winging. Ask the patient to extend both arms and push against your hand or against a wall (Fig. 23-15). Observe the scapulae. Normally, they lie close to the thorax.

In winging, the medial border of the scapula juts backward (Fig. 23-16), suspicious for weakness of the trapezius or serratus anterior muscle (seen in *muscular dystrophy*) or injury to the long thoracic nerve. In very thin individuals, the scapulae may appear “winged” even when the musculature is intact.



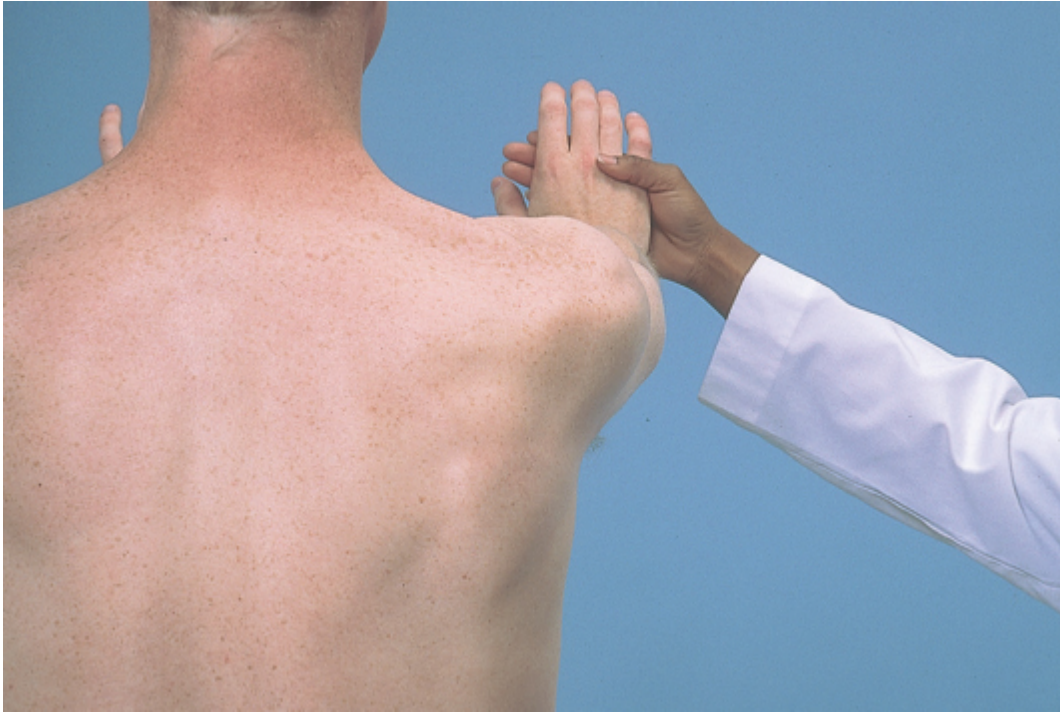

FIGURE 23-15. Testing for scapular winging.

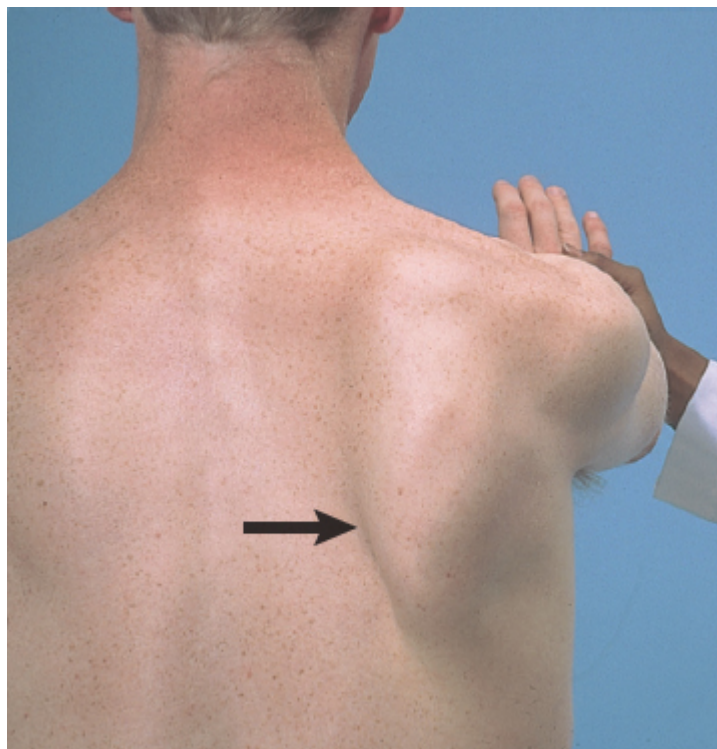

FIGURE 23-16. Scapular winging.

Palpation. Begin by palpating the bony contours and structures of the shoulder, then palpate any area of pain.

See Table 23-5, Painful Shoulders, pp. 830–831.

- Beginning medially, at the *sternoclavicular joint*, trace the clavicle laterally with your fingers to the *acromioclavicular joint*.
- From behind, follow the bony spine of the scapula laterally and upward until it becomes the acromion, the summit of the shoulder (Fig. 23-17A). Its upper surface is rough and slightly convex. Identify the anterior tip of the acromion.

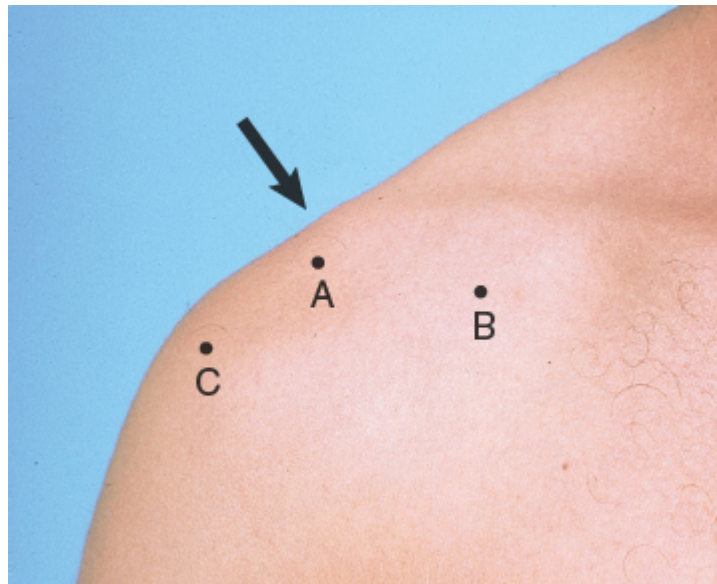

FIGURE 23-17. Surface anatomy landmarks for the right shoulder: acromion (A), coracoid process (B), and greater tubercle (C).

- With your index finger on top of the acromion, just behind its tip, press medially with your thumb to find the slightly elevated ridge that marks the distal end of the clavicle at the *acromioclavicular joint* (shown by the arrow in Fig. 23-17). Move your thumb medially and down a short step to the next bony prominence, the *coracoid process* (see Fig. 23-17B) of the scapula.
- With your thumb on the coracoid process, allow your fingers to fall on and grasp the lateral aspect of the humerus to palpate the *greater tubercle* (see Fig. 23-17C), where the SITS muscles insert.

- Next, to palpate the *biceps tendon* in the intertubercular *bicipital groove* of the right shoulder, keep your thumb on the coracoid process and your fingers on the lateral aspect of the humerus (Fig. 23-18). Remove your index finger and place it halfway between the coracoid process and the greater tubercle on the anterior surface of the arm. As you check for tendon tenderness, rolling the tendon under the fingertips may be helpful. You can also rotate the glenohumeral joint externally, locate the muscle distally near the elbow, and track the muscle and its tendon proximally into the intertubercular groove.

See also bicipital tendinitis in Table 23-5, Painful Shoulders, p. 831.

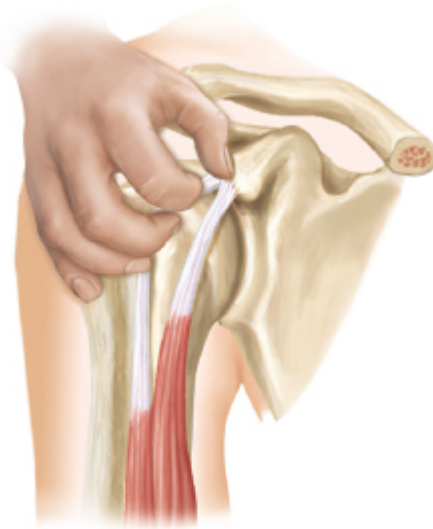

FIGURE 23-18. Palpating the bicipital tendon along the bicipital groove in the right shoulder.

- To examine the *subacromial subdeltoid bursa* and the *SITS muscles*, first passively extend the humerus by lifting the elbow posteriorly, which rotates these structures so that they are anterior to the acromion. Palpate carefully over the subacromial and subdeltoid bursae (Figs. 23-19 and 23-20).

Localized tenderness points to subacromial or subdeltoid bursitis, degenerative changes, or calcific deposits in the rotator cuff. Swelling may suggest a bursal tear that communicates with the articular cavity.

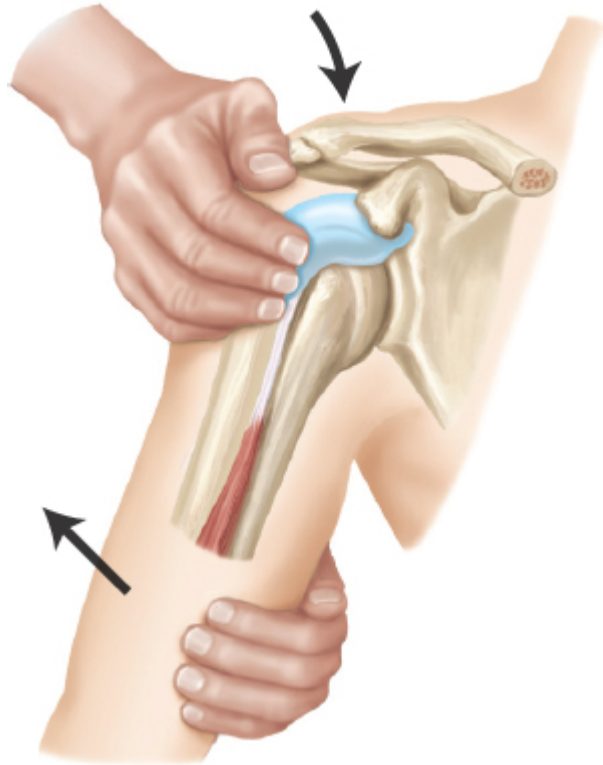

FIGURE 23-19. Extending the right humerus posteriorly to palpate the SITS muscle insertions and bursae.

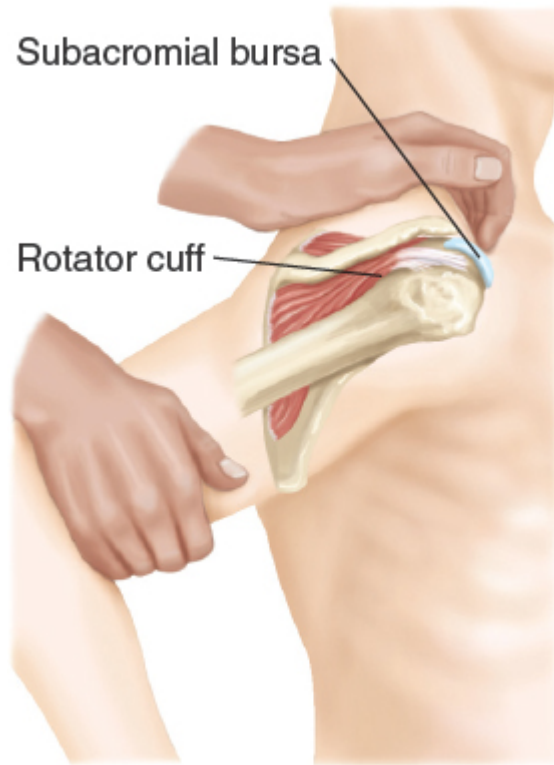

FIGURE 23-20. Palpating the subacromial bursa.

Tenderness over the SITS muscle insertions and inability to abduct the arm above shoulder level occurs in sprains; tears; and tendon rupture of the rotator cuff, most commonly the supraspinatus.

See [Table 23-5, Painful Shoulders](#), pp. 830–831.

The underlying palpable SITS muscles are:

- Supraspinatus—directly under the acromion, also traceable from the muscle belly above the scapular spine posteriorly
- Infraspinatus—posterior to supraspinatus, also traceable from the muscle belly below the scapular spine
- Teres minor—posterior and inferior to the supraspinatus, difficult to palpate
- Subscapularis—inserts anteriorly from the medial side of the humerus onto the lesser tuberosity; external rotation is needed for indirect palpation through overlying muscles

- The fibrous articular capsule and the broad flat tendons of the rotator cuff are so closely associated that they must be examined simultaneously. Swelling in the capsule and synovial membrane is often best detected by looking down on the shoulder from above. Palpate the capsule and synovial membrane beneath the anterior and posterior acromion to check for injury or arthritis.

Tenderness and effusion suggest glenohumeral joint synovitis. If the margins of the capsule and synovial membrane are palpable, a moderate-to-large effusion is present. Minimal synovitis cannot be detected on palpation.

Range of Motion. The six cardinal movements of the shoulder girdle are flexion, extension, abduction, adduction, and internal and external rotation.

Restricted ROM occurs in bursitis, capsulitis, rotator cuff tears or sprains, and tendinitis.

Standing in front of the patient, watch for smooth fluid movement as the patient performs the motions listed in [Box 23-8](#). Learn the specific muscles responsible for each motion. Note the clear simple instructions that prompt the requested patient response.

Note that to test pure glenohumeral motion, the patient should raise the arms to shoulder level at 90°, with palms facing down. To test scapulothoracic motion, the patient should turn the palms up and raise the arms an additional 60°. The final 30° tests combined glenohumeral and scapulothoracic motion.

Box 23-8. Range of Motion of the Shoulder Joint

Flexion



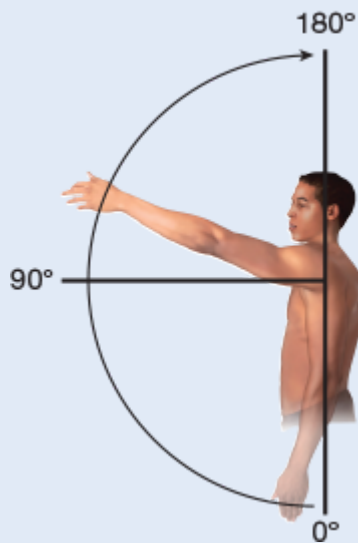

Extension



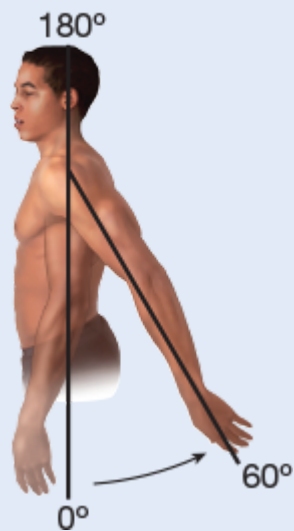

Principal Muscles Affecting Movement

Anterior deltoid, pectoralis major (clavicular head), coracobrachialis, biceps brachii

Principal Muscles Affecting Movement

Latissimus dorsi, teres major, posterior deltoid, triceps brachii (long head)

Patient Instructions

"Raise your arms in front of you and overhead."

Patient Instructions

"Raise your arms behind you."

Abduction



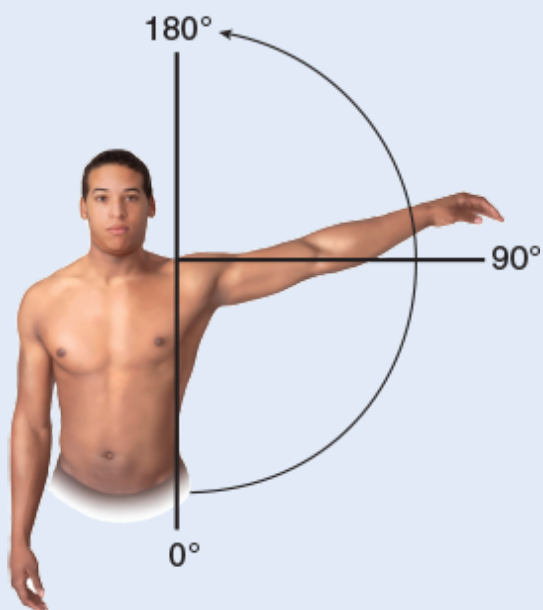

Adduction



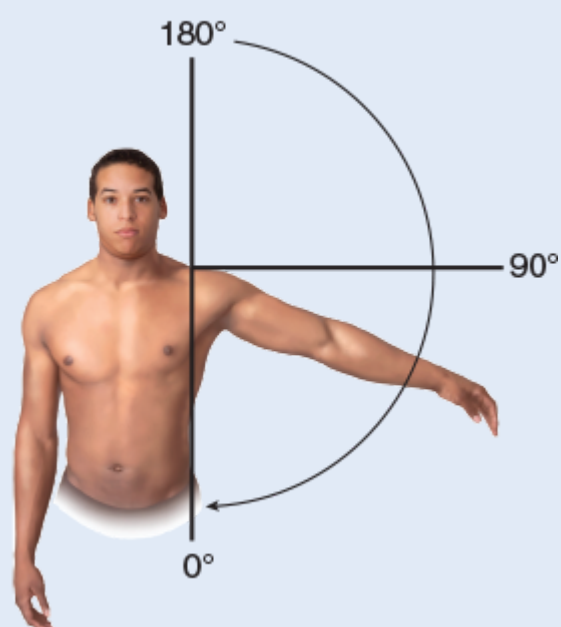

Principal Muscles Affecting Movement Principal Muscles Affecting Movement

Supraspinatus, middle deltoid, serratus anterior (via upward rotation of the scapula)

Patient Instructions

"Raise your arms out to the side and overhead."

Pectoralis major, coracobrachialis, latissimus dorsi, teres major, subscapularis

Patient Instructions

"Cross your arm in front of your body."

Internal Rotation



Principal Muscles Affecting Movement

Subscapularis, anterior deltoid, pectoralis major, teres major, latissimus dorsi

Patient Instructions

"Place one hand behind your back and try to touch your shoulder blade."

Identify the highest midline spinous process the patient is able to reach.

External Rotation



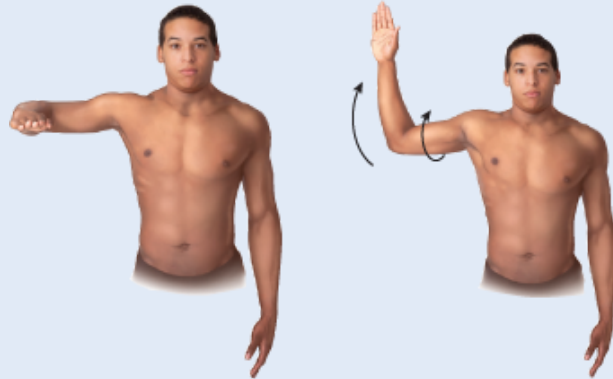

Principal Muscles Affecting Movement

Infraspinatus, teres minor, posterior deltoid, supraspinatus (especially with arm overhead)

Patient Instructions

"Raise your arm to shoulder level; bend your elbow and rotate your forearm toward the ceiling."


OR

"Place one hand behind your neck or head as if you are brushing your hair."

Special Maneuvers. Although performing these maneuvers takes supervision and practice, they increase the likelihood of identifying shoulder pathology. There are more than 150 different maneuvers for testing shoulder function ([Box 23-9](#)), but few are well studied. [Five maneuvers that have the best likelihood ratios \(LRs\) and the narrowest confidence intervals are currently recommended^{24–26}: one pain provocation test, three strength tests, and one composite test.](#) In composite tests, the patient experiences either pain or weakness during the maneuver.

- Pain provocation test: *painful arc test* (subacromial bursa and rotator cuff). This test has a positive LR of 3.7, which is the highest of all the rotator cuff maneuvers. It also has the best negative LR, 0.36, for ruling out rotator cuff disorders. Other common pain provocation tests are the *Neer* and *Hawkins* tests although their positive LRs are <2 , so they are less diagnostic.
- Strength tests: *internal rotation lag test* (subscapularis), *external rotation lag test* (supraspinatus and infraspinatus), and *drop arm test* (supraspinatus). These tests have positive LRs of 7.2, 5.6, and 3.3, respectively.
- Composite test: *external rotation resistance test* (infraspinatus). This test has a positive LR of 2.6. Another common composite test is the *empty can test*.

Box 23-9. Special Maneuvers for Examining the Shoulder Joint

Structure ^{23–26}	Maneuver/Type of Test	
Acromioclavicular Joint	<i>Crossover or crossed body adduction test.</i> Adduct the patient's arm across the chest.	
Overall Rotation	Shoulder <i>Apley scratch test.</i> Ask the patient to touch the opposite scapula using the two motions shown below.	



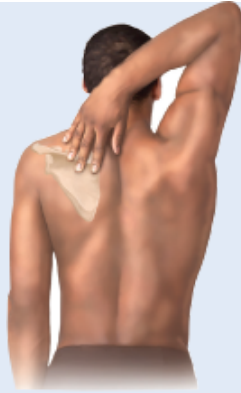

Tests abduction and external rotation.

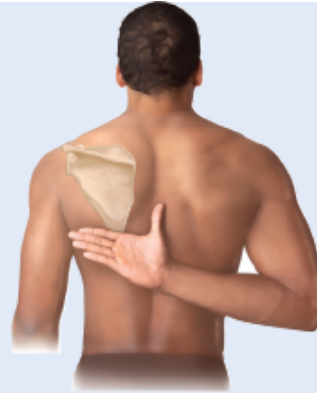

Tests adduction and internal rotation.

Rotator Cuff

Pain Provocation Tests

Painful arc test.
Fully abduct the patient's arm from 0° to 180°.



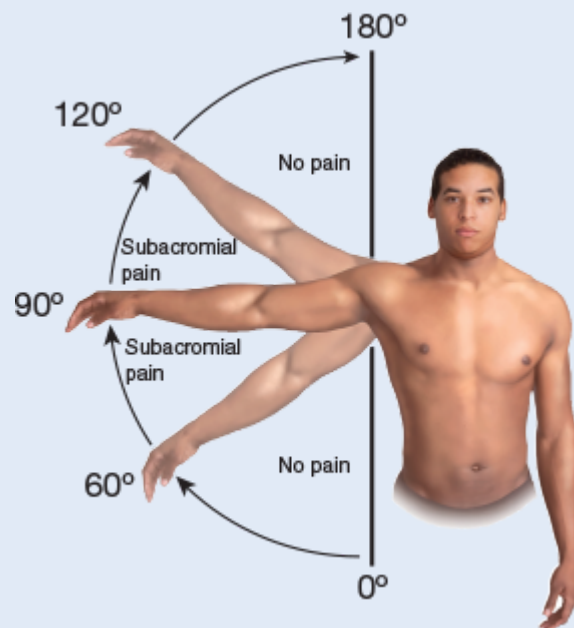

Neer impingement sign. Press on the scapula to prevent scapular motion with one hand and raise the patient's arm with the other. This compresses the greater tuberosity of the humerus against the acromion.



Hawkins impingement sign. Flex the patient's shoulder and elbow to 90° with the palm facing down. Then, with one hand on the forearm and one on the arm, rotate the arm internally. This compresses the greater tuberosity against the supraspinatus tendon and coracoacromial ligament.



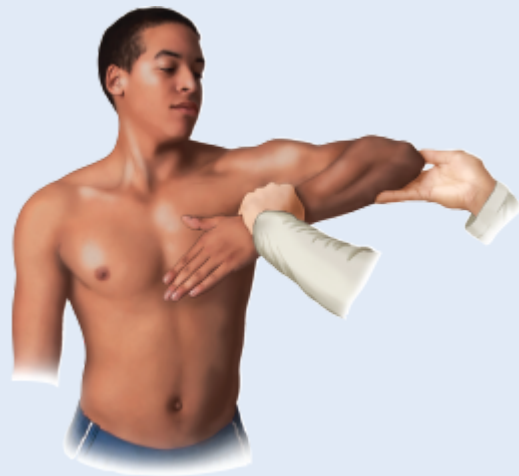

Strength Tests

External rotation lag test. With the patient's arm flexed to 90° with palm up, rotate the arm into full

external rotation and ask the patient to keep the arm in this position.

Internal rotation lag test (lift-off test). With you standing to the patient's rear, bring the dorsum of the hand behind the low back with the elbow flexed to 90°. Then grip the wrist and lift the hand off the back, which further internally rotates the shoulder. Ask the patient to keep the hand in this position as you release the wrist.



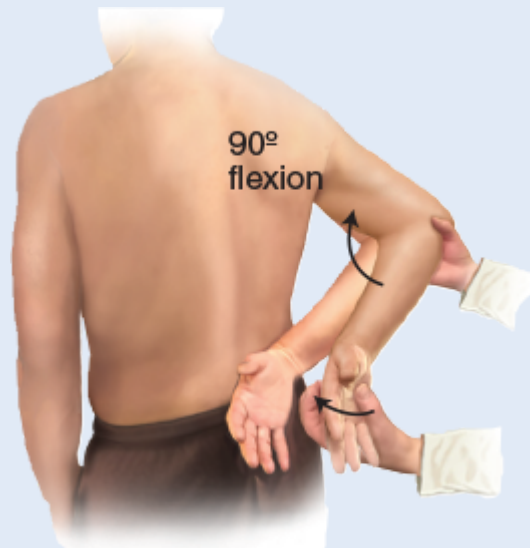

Drop-arm test. Ask the patient to fully abduct the arm to shoulder level, up to 90°, and lower it slowly. Note that abduction above shoulder level, from 90° to 120°,

reflects action of the deltoid muscle.

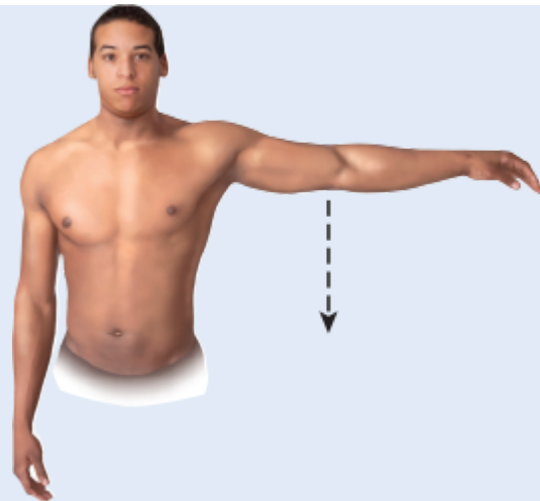

Composite Tests

External rotation resistance test. Ask the patient to adduct and flex the arm to 90°, with the thumbs turned up. Stabilize the elbow with one hand and apply pressure proximal to the patient's wrist as the patient presses the wrist outward in external rotation.



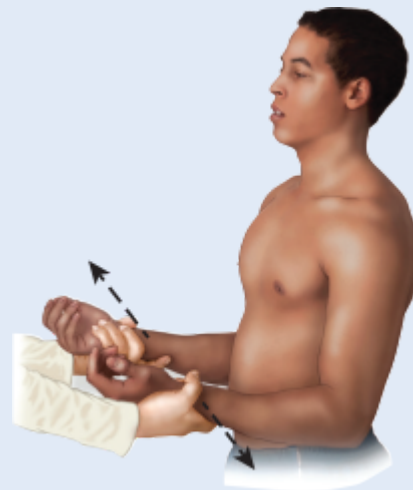

Empty can test. Elevate the arms to 90° and internally rotate the arms with the thumbs pointing down, as if emptying a can. Ask the patient to resist as you place downward pressure on the arms.



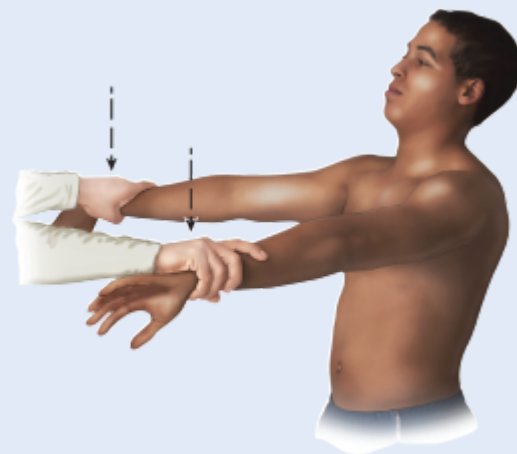

Pain with adduction is a positive test, with a positive LR of 3.7.
Acromioclavicular joint tenderness and compression tenderness

have low LR_s so are not diagnostically helpful.²³

Pain during these maneuvers suggests a rotator cuff disorder or adhesive capsulitis.

Shoulder pain from 60° to 120° is a *positive test* for a subacromial impingement/rotator cuff tendinitis disorder, with a positive LR 3.7 and a helpful negative LR of 0.36.

Pain during this maneuver is a *positive test* for a subacromial impingement/rotator cuff tendinitis disorder, with a positive LR ~1.0 to 1.6.

Compression of the rotator cuff muscles and tendons (most commonly the supraspinatus tendon) between the head of the humerus and the acromion causes “*impingement signs*,” or pain during shoulder movement.

Pain during this maneuver is a *positive test* for supraspinatus impingement/rotator cuff tendinitis, with a positive LR of ~1.5. When both the Hawkins and Neer signs are absent, the negative LR is helpful at 0.1.

Inability of the patient to maintain external rotation is a *positive test* for supraspinatus and infraspinatus disorders, with a positive LR of 7.2.

Inability of the patient to hold the hand in this position is a *positive test* for a subscapularis disorder, with a positive LR of 5.6 to 6.2 and an excellent negative LR of 0.04.

Weakness during this maneuver is a *positive test* for a supraspinatus rotator cuff tear or bicipital tendinitis, with a positive LR of 3.3.

Pain or weakness during this maneuver is a *positive test* for an infraspinatus disorder, with a positive LR of 2.6 and negative LR of 0.49. Limited external rotation points to glenohumeral disease or adhesive capsulitis.

Inability of the patient to hold the arm fully abducted at shoulder level or control lowering the arm is a *positive test* for a supraspinatus rotator cuff tear, with a positive LR of 1.3.

Elbow Joint

The elbow helps position the hand in space and stabilizes the lever action of the forearm. The elbow joint is formed by the humerus and the two bones of the forearm, the radius and the ulna (Fig. 23-21). Identify the medial and lateral epicondyles of the humerus and the olecranon process of the ulna.

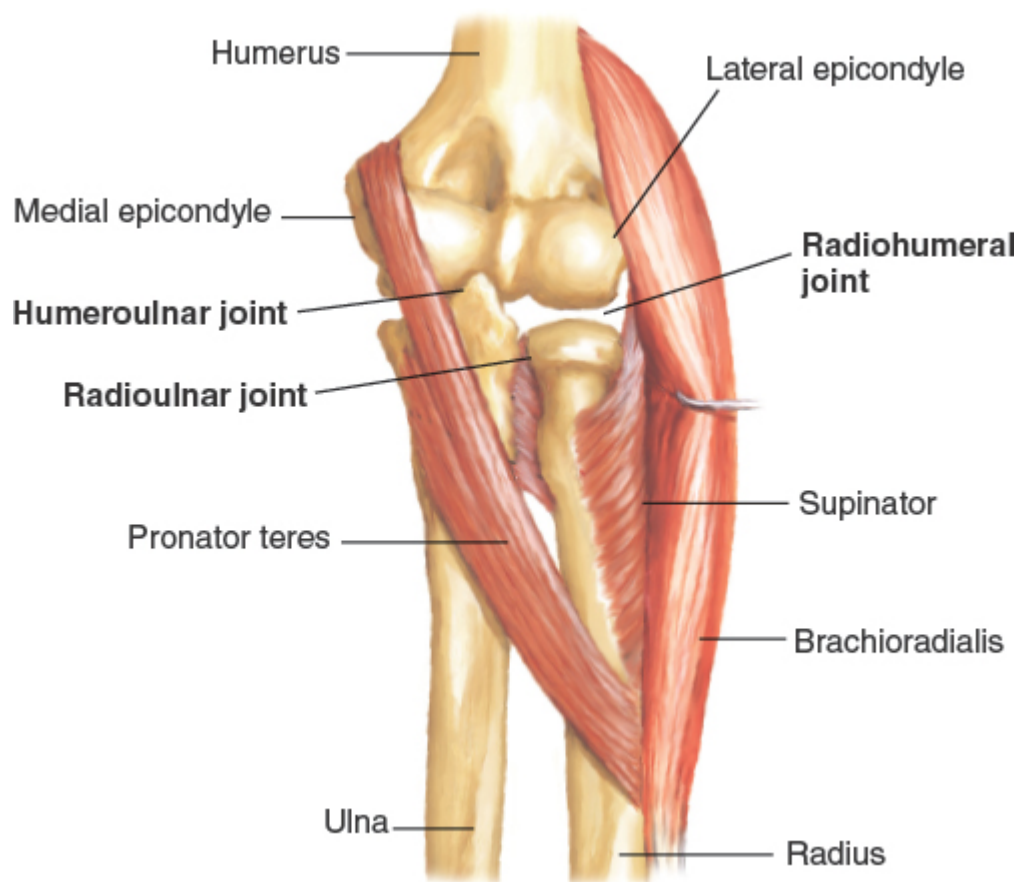

FIGURE 23-21. Anatomy of the left anterior elbow.

These bones have three articulations: the *humeroulnar joint*, the *radiohumeral joint*, and the *radioulnar joint*. All three share a large common articular cavity and an extensive synovial lining.

Muscles traversing the elbow include the *biceps* and *brachioradialis* (flexion), the *brachialis*, the *triceps* (extension), the *pronator teres* (pronation), and the *supinator* (supination).

Note the location of the *olecranon bursa* between the olecranon process and the skin (Fig. 23-22). The bursa is not normally palpable but can swell and becomes tender when inflamed. The *ulnar nerve* runs posteriorly in the ulnar groove between the medial epicondyle and the olecranon process. The radial nerve is adjacent to the lateral epicondyle. On the ventral forearm, the *median nerve* is just medial to the brachial artery in the antecubital fossa.

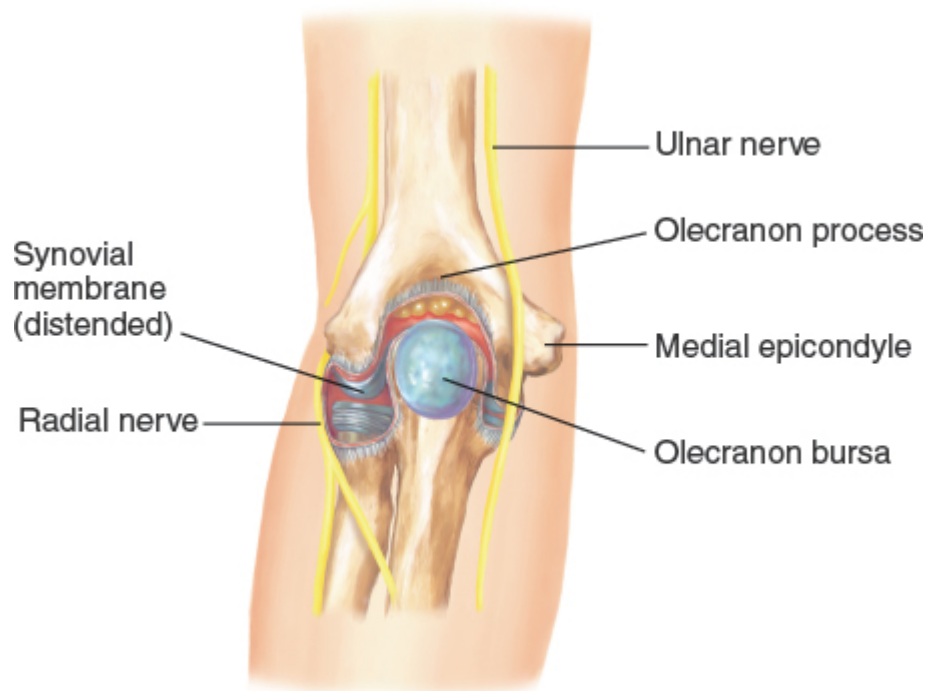

FIGURE 23-22. Left posterior elbow revealing the olecranon process and bursa.

Techniques of Examination

Key Components of the Elbow Joint Examination

- Inspect the contours of the elbow, including extensor surfaces of the ulna and olecranon process (nodules or swelling).

- Palpate the olecranon process and medial and lateral epicondyles (tenderness, warmth, displacement).
- Assess range of motion: flexion and extension and pronation and supination.
- Perform special maneuvers (if indicated): Cozen test, Mill test, and Maudsley test (lateral epicondylitis).

Inspection. Support the patient's forearm with your opposite hand so that the elbow is flexed to about 70°. Identify the medial and lateral epicondyles and the olecranon process of the ulna. Inspect the contours of the elbow, including the extensor surface of the ulna and the olecranon process. Note any nodules or swelling.

See [Table 23-6, Swollen or Tender Elbows](#), p. 832.

Swelling over the olecranon process is suspicious for olecranon bursitis (see p. 832). Inflammation of synovial fluid suggests arthritis.

Palpation. Palpate the olecranon process and press over the epicondyles for tenderness ([Fig. 23-23](#)).



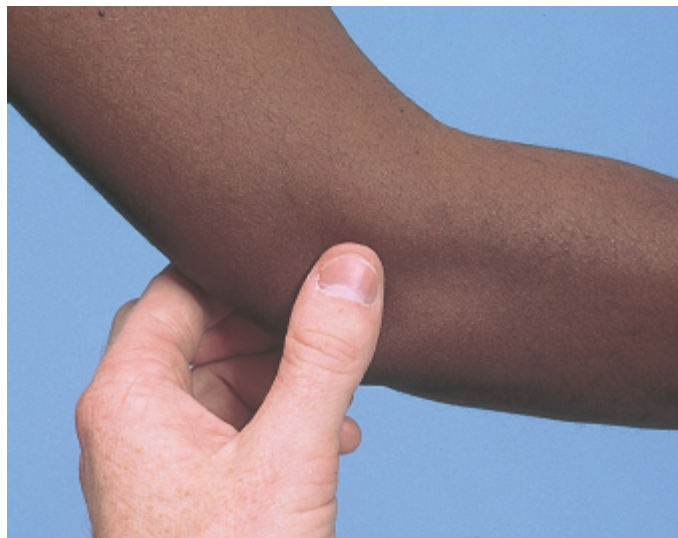

FIGURE 23-23. Palpating the epicondyles for tenderness.

Tenderness distal to the epicondyle is common in *lateral epicondylitis* (tennis elbow) and less common in *medial epicondylitis* (pitcher's or golfer's elbow).

Palpate the grooves between the epicondyles and the olecranon process, where the synovium is most easily examined. Normally the synovium and olecranon bursae are not palpable.

The sensitive *ulnar nerve* can be palpated posteriorly between the olecranon process and the medial epicondyle.

Feel for warmth in the skin or around the joint that may suggest infection or underlying inflammation.

Note any displacement of the olecranon process (Figs. 23-24 and 23-25).

The olecranon is displaced posteriorly in posterior dislocation of the elbow and supracondylar fracture.

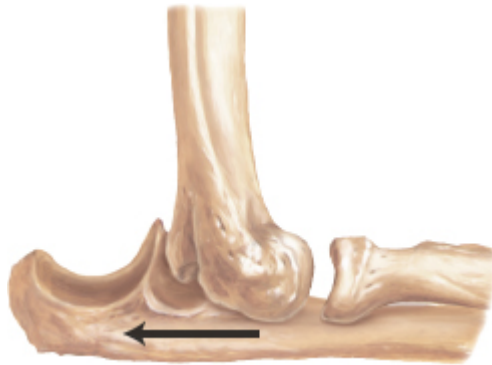

FIGURE 23-24. Posterior dislocation of the elbow.

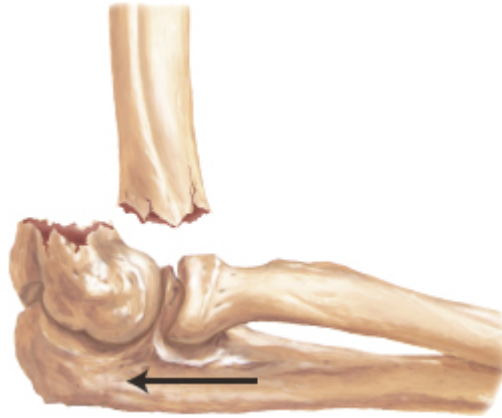

FIGURE 23-25. Supracondylar fracture of the elbow.

Range of Motion. ROM includes *flexion* and *extension* at the elbow and *pronation* and *supination* of the forearm, which also move the wrist and hand (Fig. 23-26). Note the specific muscles responsible for each motion and the instructions to the patient (Box 23-10).

Pay attention to any clicking or crepitus that may suggest underlying arthritis, loose body within the joint, or possible damage to the radial head.

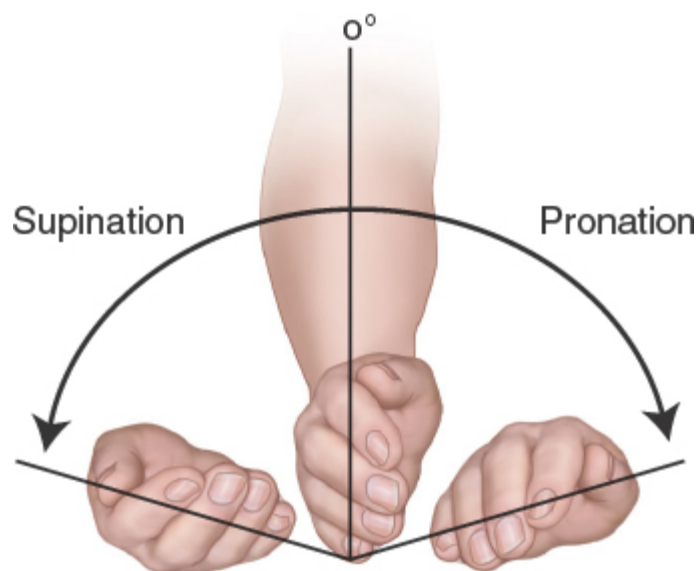

FIGURE 23-26. Elbow supination and pronation.

After injury, preservation of active ROM and full elbow extension makes fracture, intraarticular effusion, or hemarthrosis highly

unlikely.^{27,28}

Box 23-10. Range of Motion of the Elbow Joint

Elbow Movement	Primary Muscles Affecting Movement	Patient Instructions
Flexion	Biceps brachii, brachialis, brachioradialis	"Bend your elbow."
Extension	Triceps brachii, anconeus	"Straighten your elbow."
Supination	Biceps brachii, supinator	"Turn your palms up, as if carrying a bowl of soup."
Pronation	Pronator teres, pronator quadratus	"Turn your palms down."

Special Maneuvers. Patients may often complain of pain at or around the bony prominence of the lateral epicondyle that often radiates down the forearm. A number of tests have been described that reproduce this pain along the lateral epicondyle and one such maneuver is the *Cozen test* (Fig. 23-27).²⁹ Stabilize the patient's elbow and palpate the lateral epicondyle. Then ask the patient to pronate and extend the wrist against resistance. Pain should be reproduced along the lateral aspect of the elbow. Other maneuvers to reproduce the pain include passive stretching of the wrist extensors (*Mill test*) and resisted extension of the middle finger with the wrist extended (*Maudsley test*).³⁰



FIGURE 23-27. Testing for lateral epicondylitis or “tennis elbow” (Cozen test). (From Anderson MK. *Foundations of Athletic Training: Prevention, Assessment, and Management*. 6th ed. Wolters Kluwer; 2017, Fig. 18-11a.)

Reproduction of symptoms is characteristic of lateral epicondylitis. Infection³¹ and inflammatory or degenerative arthritis³² may also give rise to clinical signs mimicking lateral epicondylitis.

Wrist and Hand Joints

The wrists and hands form a complex unit of small highly active joints used almost continuously during waking hours. There is little protection from overlying soft tissue, increasing vulnerability to trauma and disability.

The wrist includes the *distal radius* and *ulna* and eight small *carpal bones* (Fig. 23-28). At the wrist, identify the bony tips of the radius and the ulna.

- The wrist joints include the *radiocarpal* or *wrist joint*, the *distal radioulnar joint*, and the *intercarpal joints* (Fig. 23-29). The joint capsule, articular disc, and synovial membrane of the wrist join the radius to the ulna and to the proximal carpal bones. On the dorsum of the wrist, locate the groove of the *radiocarpal joint*. This joint provides most of the flexion and extension at the wrist because the ulna does not articulate directly with the carpal bones.



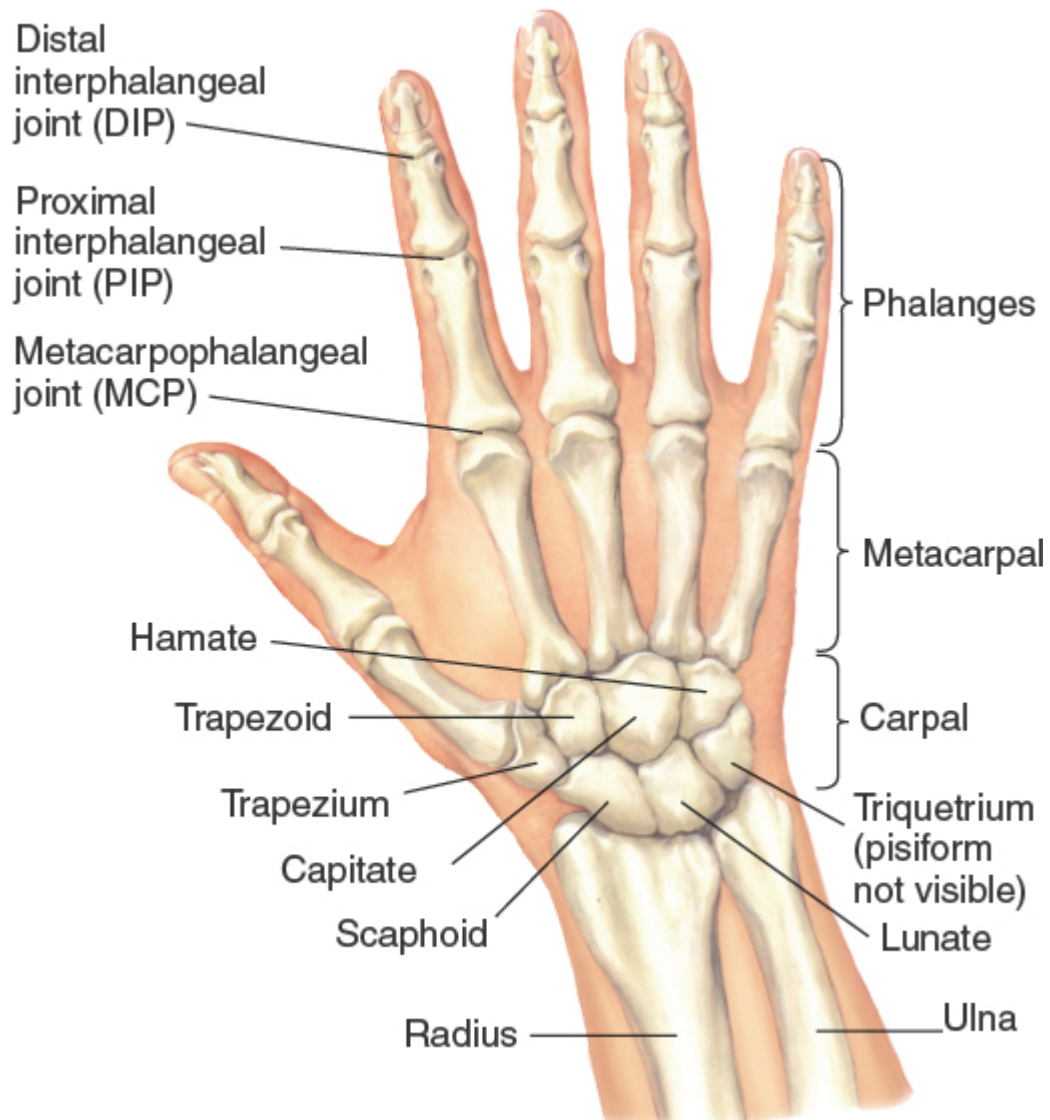

FIGURE 23-28. Anatomy of the right wrist and hand.

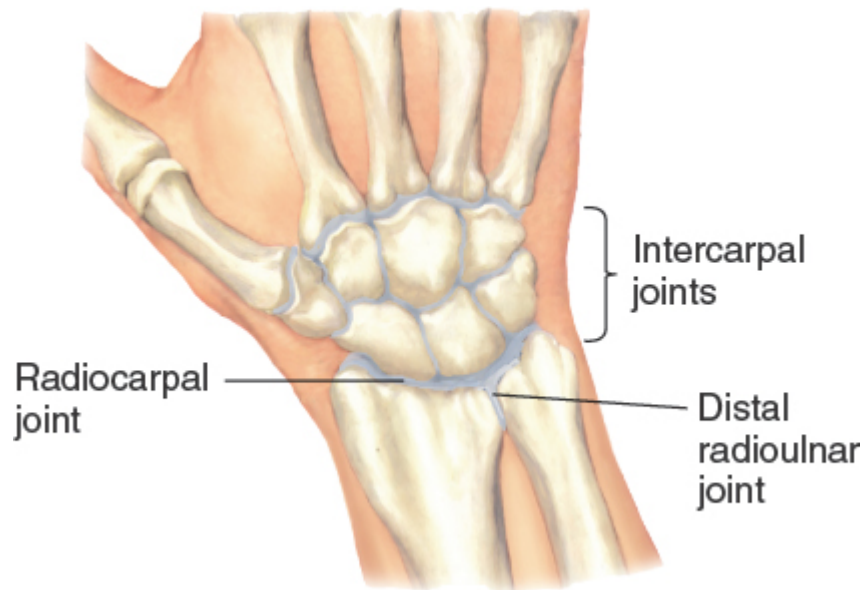

FIGURE 23-29. Joints of the right wrist.

Identify the *carpal bones* distal to the wrist joint; each of the five *metacarpals*; and the *proximal*, *middle*, and *distal phalanges*. Note that the thumb has only two phalanges.

The numerous joints of the wrist and hand make the hands unusually dexterous. The joints of the hand include the *metacarpophalangeal joints* (MCPs), the *proximal interphalangeal joints* (PIPs), and the *distal interphalangeal joints* (DIPs).

Flex the fingers and find the groove marking the MCP joint of each finger ([Fig. 23-30](#)). It is distal to the knuckle and is best felt on either side of the extensor tendon.

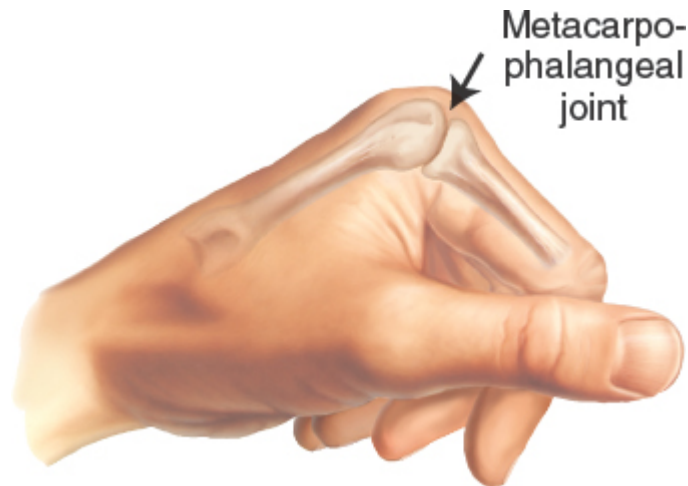

FIGURE 23-30. Metacarpophalangeal joints.

Degenerative changes at the first carpometacarpal joint of the thumb are more common in women.

Wrist flexion arises from the two carpal muscles, located on the radial and ulnar surfaces. Two radial and one ulnar muscle provide wrist extension. Supination and pronation are powered by muscle contraction in the forearm.

The thumb is powered by three muscles that form the thenar eminence and provide flexion, abduction, and opposition. The muscles of extension originate in the forearm and extend to the thumb along the radial margin. Movement in the digits depends on action of the flexor and extensor tendons of muscles in the forearm.

The intrinsic muscles of the hand attaching to the metacarpal bones are involved in flexion (*lumbricals*), abduction (*dorsal interossei*), and adduction (*palmar interossei*) of the fingers.

Soft tissue structures including tendons, tendon sheaths, and muscles are especially important to movement of the wrist and hand. Six extensor tendons and two flexor tendons pass across the wrist and hand to insert on the fingers. Through much of their course these tendons travel in tunnel-like *sheaths*, generally palpable only when swollen or inflamed.

Be familiar with the structures of the *carpal tunnel*, a channel beneath the palmar surface of the wrist and proximal hand (Fig. 23-31). The channel

contains the sheath and flexor tendons for the thumb and fingers as well as the *median nerve*.

Holding the tendons and tendon sheath in place is a transverse ligament, the *flexor retinaculum*. The median nerve lies between the flexor retinaculum and the tendon sheath. The median nerve provides sensation to the palm and the palmar surface of most of the thumb, the second and third digits, and half of the fourth digit. It also innervates the thumb muscles of flexion, abduction, and opposition.

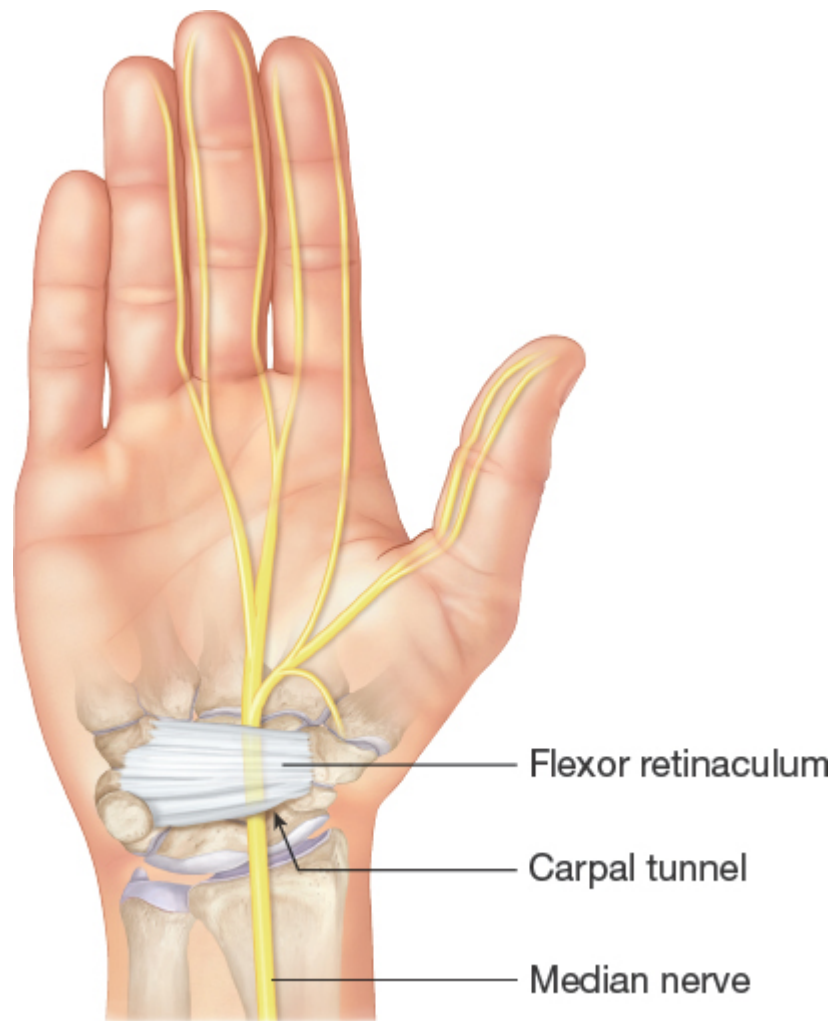

FIGURE 23-31. Carpal tunnel of the right hand.

Also learn the distribution of the median, radial, and ulnar nerve innervations of the wrist and hand (Figs. 23-32 and 23-33).

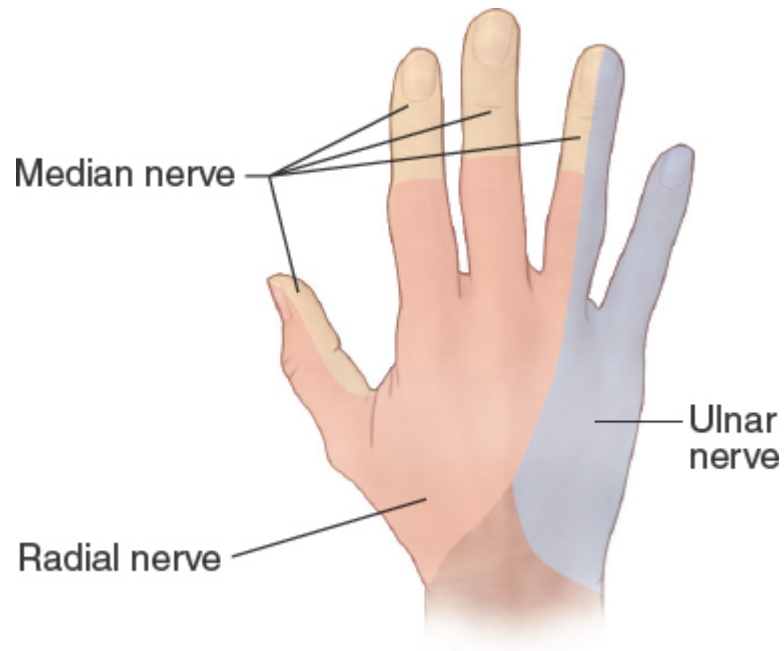

FIGURE 23-32. Peripheral innervation of the right hand (dorsal view).



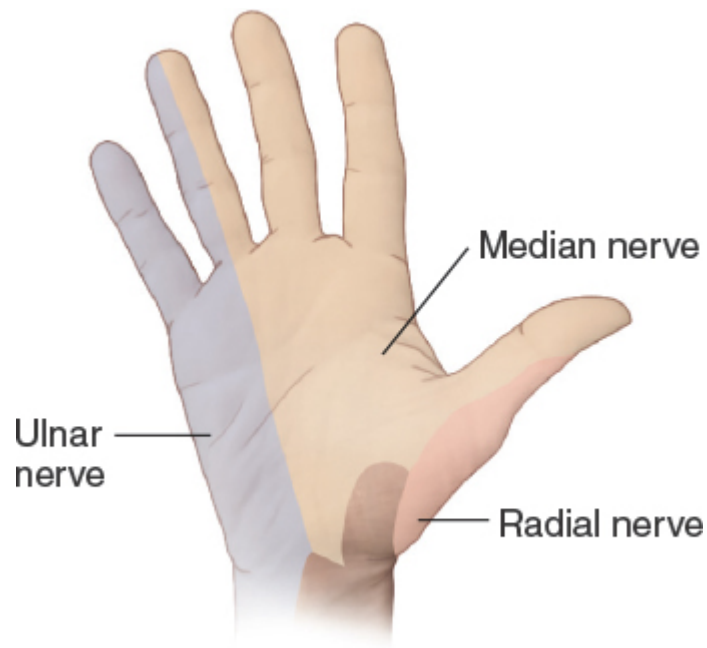

FIGURE 23-33. Peripheral innervation of the right hand (palmar view).

Techniques of Examination

Key Components of the Wrist Joint and Hand Examination

- Inspect position of the hands in motion and at rest; inspect the wrist, hand, and finger bones (swelling, deformities, angulation); thenar and hypothenar eminences (atrophy); and flexor tendons (thickening, contractures).
- Palpate the distal radius and ulna, radial styloid bone, and anatomic snuffbox (tenderness); the carpal bones (tenderness, excessive movement); the metacarpals and proximal, middle, and distal phalanges, wrist joint, MCPs, and PIPs (swelling, boggiess, tenderness).
- Assess range of motion. *Wrist*: flexion and extension, abduction (radial deviation) and adduction (ulnar deviation). *Fingers (MCP, PIP, DIP)*: flexion and extension and abduction and adduction. *Thumb*: flexion and extension, abduction and adduction, and opposition.
- Perform special maneuvers (if indicated): hand grip strength, tests for thumb tenosynovitis (Finkelstein test), and nerve entrapment neuropathy (sensation, thumb abduction and opposition, Tinel sign, Phalen sign).

Inspection. Inspect the position of the hands in motion for smooth, natural movement. When the fingers are relaxed, they should be slightly flexed; the fingernail edges should be in parallel.

Guarded movement suggests injury. Flexor tendon damage causes abnormal finger alignment.

Inspect the palmar and dorsal surfaces of the wrist and hand carefully for swelling over the joints or signs of trauma.

Diffuse swelling is common in arthritis or infection. Local swelling may suggest a ganglion cyst or focal thickening of a tendon or tendon sheath as seen in *flexor tenosynovitis* (trigger finger). Laceration, puncture, injection marks, burn, or erythema result from trauma. See Table 23-7, Arthritis in the Hands, p. 833, and Table 23-8, Swellings and Deformities of the Hands, p. 834.

Note any deformities of the wrist, hand, or finger bones, as well as any angulation.

Heberden nodes (hard dorsolateral nodules on the DIP joints) and *Bouchard nodes* (hard dorsolateral nodules on the PIP joints) are common findings in OA. In RA, inspect for symmetric deformity in the PIP, MCP, and wrist joints. In later stages, you may see MCP subluxation and ulnar deviation. Of note, the DIP tends to be less affected in RA.

Observe the contours of the palm, namely the *thenar* and *hypothenar* eminences.

Thenar atrophy can occur in median nerve compression from carpal tunnel syndrome (sensitivity <50%; specificity >82% to 99%).³³ In ulnar nerve compression, there is hypothenar atrophy.

Note any thickening of the flexor tendons or flexion contractures in the fingers.

Dupuytren flexion contractures occur in the third, fourth, and fifth fingers and arise from thickening of the palmar fascia (see p. 834). As mentioned earlier, trigger digits are caused by stenosing tenosynovitis.³⁴

Palpation. At the wrist, palpate the distal radius and ulna on the lateral and medial surfaces (Fig. 23-34). Palpate the groove of each wrist joint with your thumbs on the dorsum of the wrist, your fingers beneath it. Note any swelling, bogginess, or tenderness.



FIGURE 23-34. Palpating the left wrist joint.

Tenderness over the distal radius after a fall is suspicious for a Colles fracture. Bony step-offs may also suggest fracture.

In RA, there is often persistent bilateral swelling and/or tenderness.

Palpate the *radial styloid bone* and the *anatomic snuffbox*, a hollowed depression just distal to the radial styloid process formed by the abductor and extensor muscles of the thumb (Fig. 23-35). The “snuffbox” is more visible with abduction of the thumb.



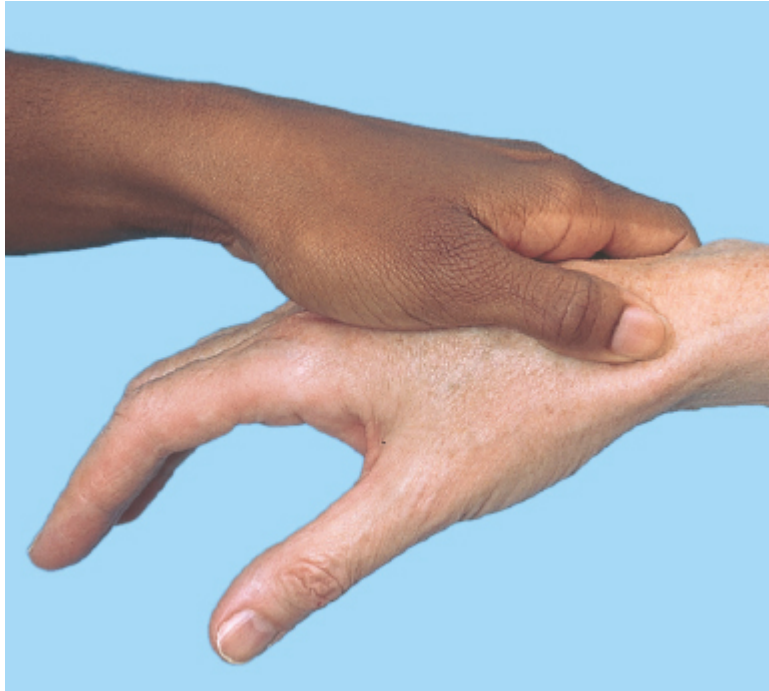

FIGURE 23-35. Palpating the anatomic snuffbox.

Tenderness over the extensor and abductor tendons of the thumb at the radial styloid occurs in de Quervain tenosynovitis and gonococcal tenosynovitis. See [Table 23-9](#), Tendon Sheath, Palmar Space, and Finger Infections, p. 835.

“Snuffbox” tenderness with the wrist in ulnar deviation and pain at the scaphoid tubercle are suspicious for occult scaphoid fracture.³⁵ Poor blood supply increases risk of scaphoid bone avascular necrosis, making this a diagnosis that should not be missed.

Palpate the carpal bones lying distal to the wrist joint and then each of the metacarpals and the proximal, middle, and distal phalanges ([Fig. 23-36](#)). Attempt to move the carpal bones relative to each other. There should be little to no movement.

FIGURE 23-36. Palpating the MCP joints of the left hand.

Excessive movement of any carpal bones, especially when painful, may suggest underlying ligament laxity or disruption that can result from trauma.

Compress the MCP joints by squeezing the hand from each side between the thumb and fingers. Alternatively, use your thumb to palpate each MCP joint just distal to and on each side of the extensor tendons as your index finger feels the head of the metacarpal in the palm. Note any swelling, boggiess, or tenderness.

The MCPs are often boggy or tender in RA but are rarely involved in OA. Pain with compression also occurs in posttraumatic arthritis. Focal tenderness after trauma may suggest underlying fracture.

Now examine the fingers and thumb. Palpate the medial and lateral aspects of each PIP joint between your thumb and index finger, again checking for swelling, boggiess, bony enlargement, or tenderness. Using the same techniques, examine the DIP joints ([Fig. 23-37](#)).

FIGURE 23-37. Palpating the DIP joints.

Bouchard nodes in the PIPs are a classic sign of OA. Heberden nodes, which are more common than Bouchard nodes, are similar bony swellings that develop in the DIPs of patients with OA (Fig. 23-38).



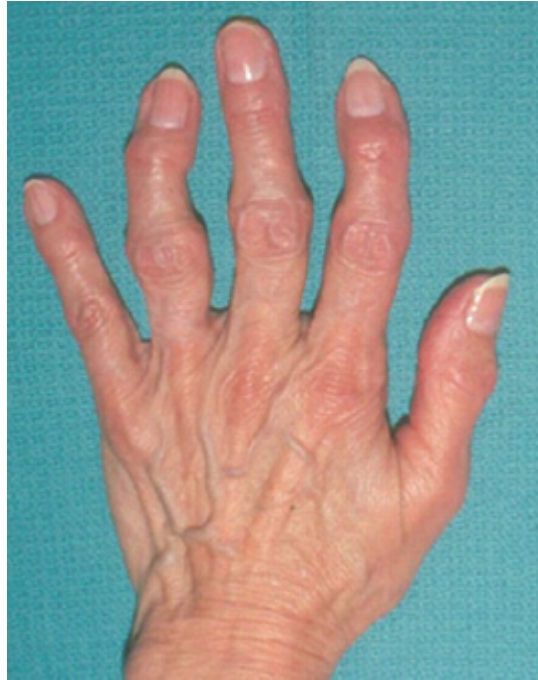

FIGURE 23-38. Heberden nodes (DIPs) and Bouchard nodes (PIPs) in a patient with classic hand osteoarthritis. (Modified from Ballantyne JC, et al. *Bonica's Management of Pain*. 5th ed. Wolters Kluwer; 2019, Fig. 34-3.)

Palpate along the tendons inserting on the thumb and fingers looking for tenderness, erythema, or inflammation. Examine for any focal thickening.

Tenderness and swelling occur in *tenosynovitis*, or inflammation of the tendon sheaths. De Quervain tenosynovitis involves the extensor and abductor tendons of the thumb as they cross the radial styloid in the first dorsal compartment of the wrist.

See [Table 23-9](#), Tendon Sheath, Palmar Space, and Finger Infections, p. 835.

Range of Motion: Wrist Joint. The specific muscles responsible for each movement are described in [Box 23-11](#). During your examination, use clear instructions that prompt the patient to properly follow your directions to ensure you examine all active ROM. For techniques of testing wrist muscle strength, turn to [Chapter 24](#), Nervous System, pp. 881–883.

Arthritis, tenosynovitis, and Dupuytren contracture all impair ROM ([Figs. 23-39](#) and [23-40](#)). See [Table 23-8](#), Swellings and Deformities of the Hands, p. 834.

Box 23-11. Range of Motion of the Wrist Joint

Wrist Movement	Primary Muscles Affecting Movement	Patient Instructions
Flexion	Flexor carpi radialis, flexor carpi ulnaris	"With palms down, point your fingers toward the floor."
Extension	Extensor carpi ulnaris, extensor carpi radialis longus, extensor carpi radialis brevis	"With palms down, point your fingers toward the ceiling."
Adduction (ulnar deviation)	Flexor carpi ulnaris Extensor carpi ulnaris	"With palms down, move your fingers toward the midline."
Abduction (radial deviation)	Flexor carpi radialis Extensor carpi radialis longus and brevis Occasional contribution from abductor pollicis longus	"With palms down, move your fingers away from the midline."

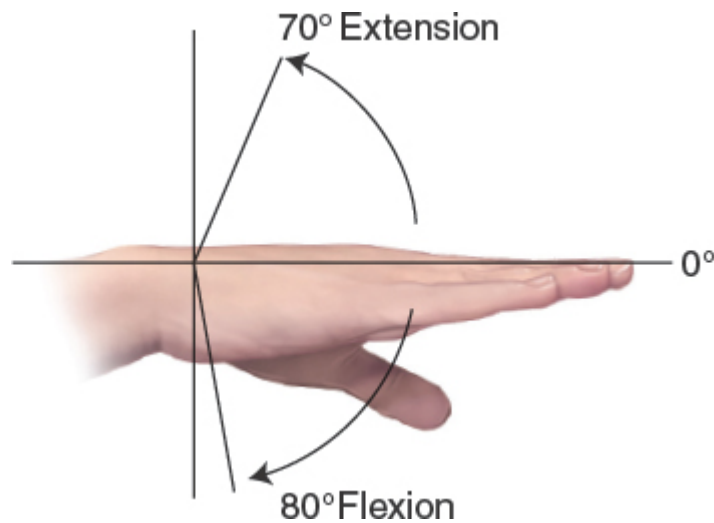

FIGURE 23-39. Wrist flexion and extension.

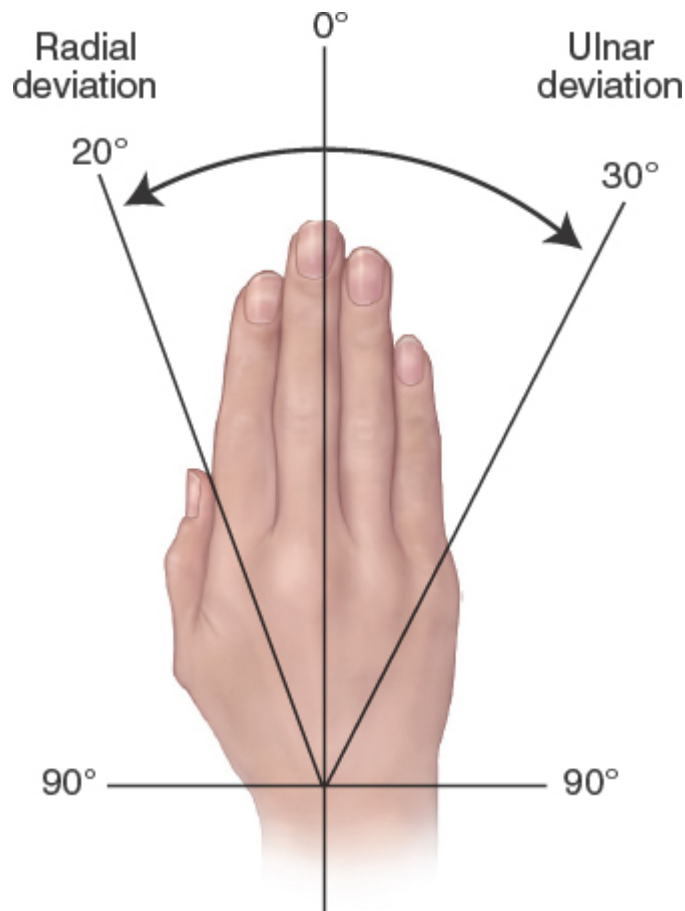

FIGURE 23-40. Wrist abduction (radial) and adduction (ulnar) deviation.

See p. 772 for discussion of pronation and supination, which also involve the wrist and hand.

Range of Motion: Fingers and Thumb. Assess flexion, extension, abduction, and adduction of the fingers.

- *Flexion and extension (Fig. 23-41).* To test the lumbricals and finger flexor muscles, ask the patient to: “*Bend your fingers and thumb into your palm and make a fist.*” To test *extension* of the finger extensor muscles, ask the patient to: “*Straighten out your fingers and thumb.*” At the MCPs, the fingers may extend beyond the neutral position.



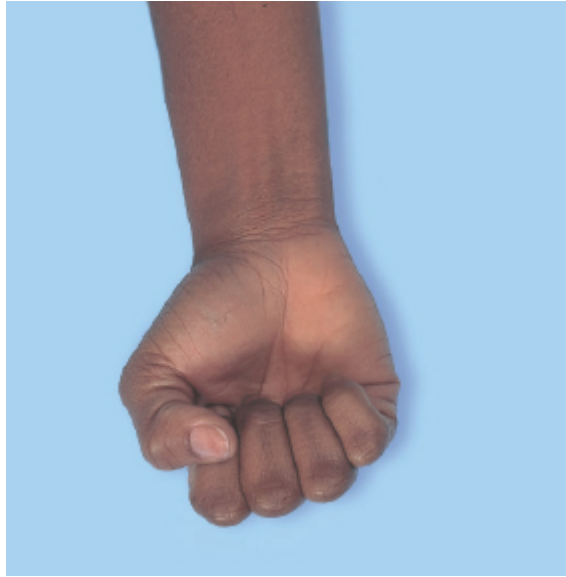

FIGURE 23-41. Testing finger flexion.

Test the flexion and extension of the PIP and DIP joints. The fingers should open and close easily.

- *Abduction* and *adduction* (Fig. 23-42). Ask the patient to spread the fingers apart (abduction from dorsal interossei) and back together (adduction from palmar interossei). Check for smooth, coordinated movement.

Inspect for impaired hand movement or deformity in arthritis, trigger finger, and Dupuytren contracture as discussed previously.

- At the *thumb*, assess *flexion*, *extension*, *abduction*, *adduction*, and *opposition*. Each of these movements is powered by a related muscle of the thumb.



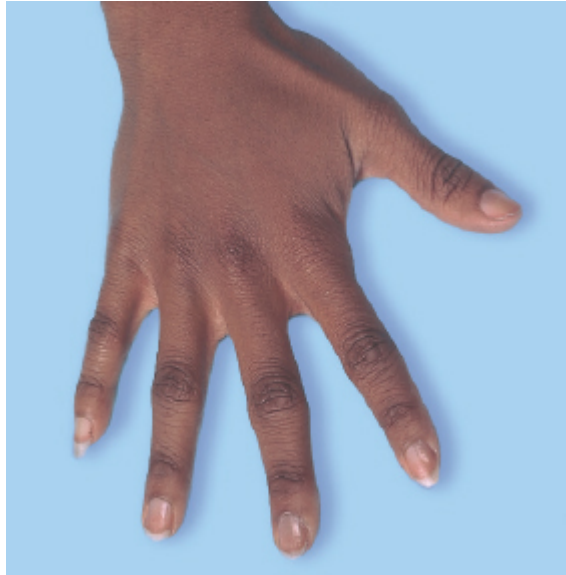

FIGURE 23-42. Testing finger abduction.

Ask the patient to move the thumb across the palm and touch the base of the fifth finger to test *flexion* (Fig. 23-43) and then to move the thumb back across the palm and away from the fingers to test *extension* (Fig. 23-44).



FIGURE 23-43. Testing thumb flexion. (Modified from Moore KL et al. *Clinically Oriented Anatomy*. 8th ed. Wolters Kluwer; 2018, Fig. 3-76.)

FIGURE 23-44. Testing thumb extension. (Modified from Moore KL et al. *Clinically Oriented Anatomy*. 8th ed. Wolters Kluwer; 2018, Fig. 3-76.)

- Next, ask the patient to place the fingers and thumb in the neutral position with the palm up, then have the patient move the thumb anteriorly away from the palm to assess *abduction* and back down for *adduction* (Fig. 23-45). To test *opposition*, or movements of the thumb across the palm, ask the patient to touch the thumb to each of the other fingertips (Fig. 23-46).

FIGURE 23-45. Testing thumb abduction and adduction. (Modified from Moore KL et al. *Clinically Oriented Anatomy*. 8th ed. Wolters Kluwer; 2018, Fig. 3-76.)



FIGURE 23-46. Testing thumb opposition. (Modified from Moore KL et al. *Clinically Oriented Anatomy*. 8th ed. Wolters Kluwer; 2018, Fig. 3-76.)

Special Maneuvers

Hand Grip Strength. Ask the patient to grasp your second and third fingers as tightly as possible (Fig. 23-47). This tests function of wrist joints, the finger

flexors, and the intrinsic muscles and joints of the hand. It is always important to determine if weakness is related to pain or true inability to perform the desired action.



FIGURE 23-47. Testing hand grip strength.

Decreased grip strength is a positive test for weakness of the finger flexors and/or intrinsic muscles of the hand. It can also result from inflammatory or degenerative arthritis, carpal tunnel syndrome, epicondylitis, cervical radiculopathy and other nerve disorders of the arm and hand.

Grip weakness plus wrist pain are often present in de Quervain tenosynovitis.

Testing for Tenosynovitis. Ask the patient to grasp the thumb against the palm and then move the wrist toward the midline in ulnar deviation (*Finkelstein test*), as shown in [Figure 23-48](#).

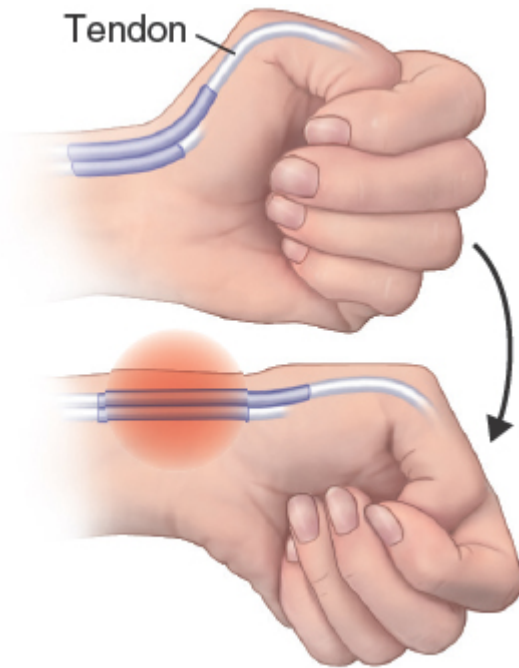

FIGURE 23-48. Testing for thumb tenosynovitis (Finkelstein test).

A full examination of the wrist and hand involves detailed testing of muscle strength and sensation, found in [Chapter 24, Nervous System](#), pp. 873–875.

Pain during this maneuver identifies de Quervain tenosynovitis (“gamer’s thumb”) from inflammation of the abductor pollicis longus and extensor pollicis brevis tendons and tendon sheaths.

Tests for Nerve Entrapment Neuropathy (Thumb Abduction and Opposition, Tinel Sign, Phalen Sign). For complaints of nocturnal hand or arm numbness (*paresthesias*), dropping objects, inability to twist lids off jars, aching at the wrist or even the forearm, and numbness of the first three digits, [test for carpal tunnel syndrome, the most common entrapment neuropathy, involving compression of the median nerve](#). Be aware that even though the first three fingers are usually involved, patients may report involvement of the whole hand.

Forceful repetitive handwork with prolonged wrist extension (such as keyboarding) and mail sorting, vibration, cold exposure, wrist anatomy, pregnancy, RA, diabetes, and hypothyroidism are risk factors for carpal tunnel syndrome.

Grossly assess the median, radial, and ulnar nerve sensory innervations in the wrist and hand (see Figs. 23-32 and 23-33). You can test sensation as follows:

- Pulp of the index finger—median nerve

Decreased sensation in the median nerve territory is a common sign of *carpal tunnel syndrome* (sensitivity to pinprick and two-point discrimination <50%; specificity >85%; positive LR of hypalgesia is 3.1).^{35,36}

- Pulp of the fifth finger—ulnar nerve
- Dorsal web space of the thumb and index finger—radial nerve

To test *thumb abduction*, ask the patient to raise the thumb straight up away from the palm at a 90° angle from the hand as you apply downward resistance (Fig. 23-49). You can also test *thumb opposition* by asking the patient to touch the thumb to the fifth fingertip as you apply outward pressure against the base of the thumb.



FIGURE 23-49. Testing for carpal tunnel syndrome (thumb abduction).

Weakness on thumb abduction or opposition is a *positive test*. The abductor pollicis longus is innervated only by the median

nerve. The opponens pollicis is also only innervated by the median nerve.^{35,37}

Test the *Tinel sign* by repeatedly tapping over the course of the median nerve in the carpal tunnel, as shown in Figure 23-50.



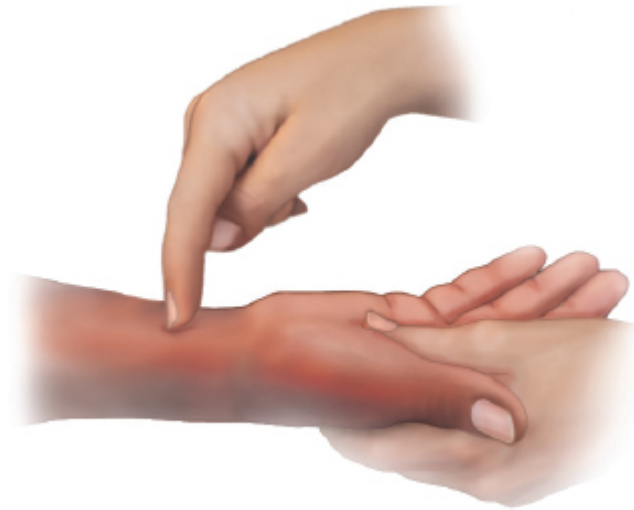

FIGURE 23-50. Testing for carpal tunnel syndrome (Tinel sign).

Shooting pain, aching, or worsening numbness in the median nerve distribution is a *positive test* (sensitivity 23% to 60%; specificity 64% to 91%; $LR \leq 1.5$).³⁶

To test the *Phalen sign*, ask the patient to hold the wrists in full flexion and juxtaposing the dorsum of each hand against each other for 60 seconds with the elbows fully extended (Fig. 23-51). Alternatively, ask the patient to press the backs of both hands together to form right angles. These maneuvers compress the median nerve.



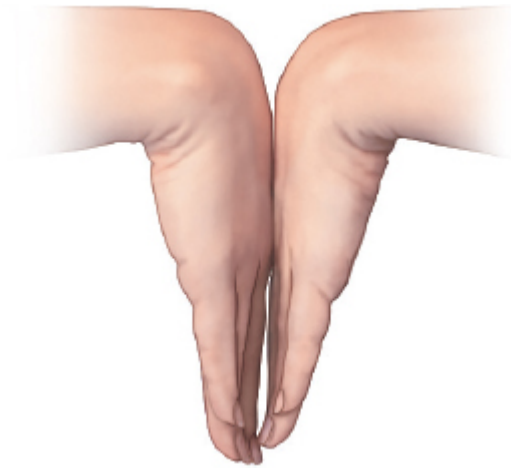

FIGURE 23-51. Testing for carpal tunnel syndrome (Phalen sign).

Numbness and tingling in the median nerve distribution within 60 seconds is a *positive test* (sensitivity 10% to 91%; specificity 33% to 86%; LR ≤ 1.5).³⁶ Of note, it may not take a full 60 seconds for the patient to experience symptoms.

Tinel and Phalen signs do not reliably predict positive electrodiagnosis of carpal tunnel disease.³⁷

Vertebral Spine

The vertebral column, or spine, is the central supporting structure of the trunk and back. The *concave curves* of the cervical and lumbar spine and the *convex curves* of the thoracic and sacrococcygeal spine help distribute upper body weight to the pelvis and lower extremities and cushion the concussive impact of walking or running.

The complex mechanics of the back reflect the coordinated action of:

- Vertebrae and intervertebral discs
- An interconnecting system of ligaments between anterior vertebrae and posterior vertebrae, ligaments between the spinous processes, and ligaments between the lamina of two adjacent vertebrae
- Large superficial muscles, deeper intrinsic muscles, and muscles of the abdominal wall

The vertebral column contains 24 vertebrae stacked on the sacrum and coccyx (Box 23-12). A typical vertebra contains sites for joint articulations, weight bearing, and muscle attachments as well as foramina for the spinal nerve roots and peripheral nerves. Anteriorly, the *vertebral body* supports weight bearing. The posterior *vertebral arch* encloses the spinal cord. Review the location of the vertebral processes and foramina, with particular attention to:

- *Spinous process* projecting posteriorly in the midline and the two *transverse processes* (where muscles attach) at the junction of the *pedicle* and the *lamina*
- *Articular processes*—two on each side of the vertebra, one facing up and one facing down, at the junction of the pedicles and laminae, often called *articular facets*
- *Vertebral foramen* enclosing the spinal cord, the *intervertebral foramen* formed by the inferior and superior articulating process of adjacent vertebrae that create a channel for the spinal nerve roots to exit, and the *transverse foramen* for the vertebral artery in the cervical vertebrae only

Box 23-12. Representative Cervical and Lumbar Vertebrae

C4–C5 Coronal and Lateral Views



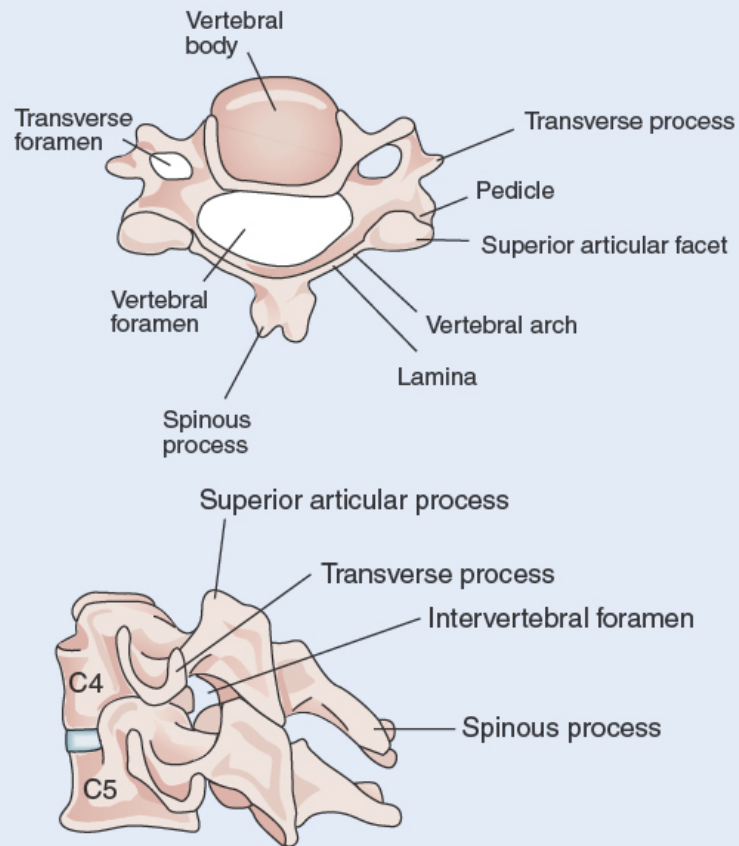

T12–L1 Coronal and Lateral Views





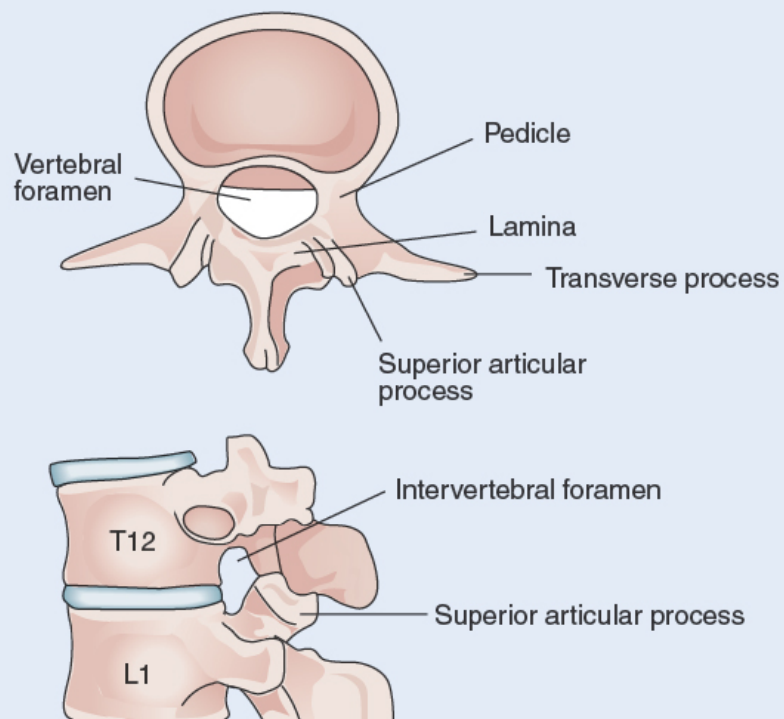

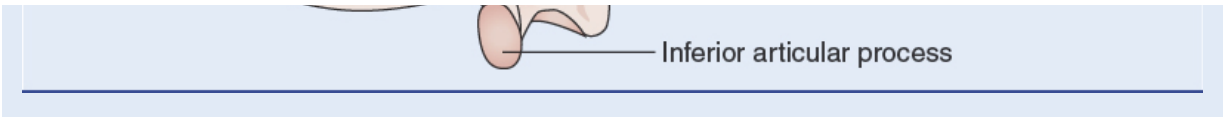

The proximity of the spinal cord and spinal nerve roots to their bony vertebral casing and the intervertebral discs makes them especially vulnerable to disc herniation, impingement from degenerative changes in the vertebrae and facets, and trauma.

The spine has slightly movable cartilaginous joints between the vertebral bodies and between the articular facets. Between the vertebral bodies are the *intervertebral discs* that each consist of a soft mucoid central core called the *nucleus pulposus*, which is rimmed by tough fibrous tissue called the *annulus fibrosis*. The intervertebral discs cushion movement between vertebrae and allow the vertebral column to curve, flex, and bend.

The flexibility of the spine is largely determined by the angle of the articular facet joints relative to the plane of the vertebral body and varies at different levels of the spine, with the lower spine generally being less moveable than the upper spine. Note that the vertebral column angles sharply posterior at the *lumbosacral junction* and becomes immovable.

The mechanical stress at this angulation contributes to the risk for disc herniation and subluxation/slippage (*spondylolisthesis*) of L5 on S1.

The *trapezius* and *latissimus dorsi* form the large, outer layer of muscles attaching to each side of the spine (Fig. 23-52). They overlie two deeper muscle layers: a layer attaching to the head, neck, and spinous processes (*splenius capitis*, *splenius cervicis*, and *sacrospinalis*) and a layer of smaller intrinsic muscles between vertebrae. A large group of paraspinal muscles (*iliocostalis*, *longissimus*, and *spinalis*) run vertically along the remainder of the spine and assist with stabilization, extension, and rotation of the spine. Muscles attaching to the anterior surface of the vertebrae, including the *psoas* muscle and muscles of the abdominal wall, assist with flexion and pelvic/hip stabilization.

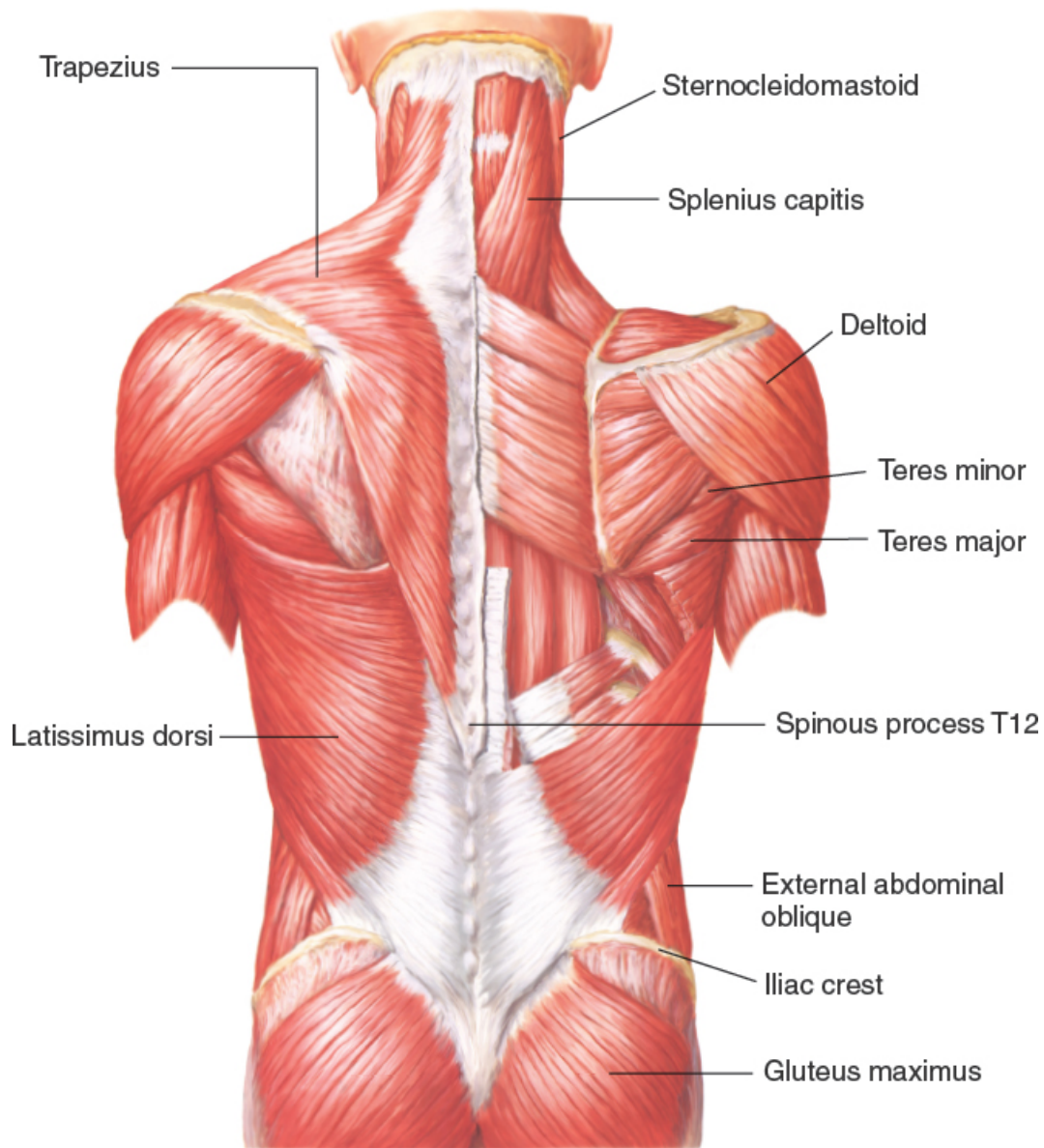

FIGURE 23-52. Muscles of the back.

Techniques of Examination

Key Components of the Vertebral Spine Examination

- Inspect posture; inspect cervical, thoracic, and lumbar curves laterally; and inspect upright spinal column, alignment of shoulders, iliac crests, and gluteal folds from posteriorly.

- Palpate vertebral spinous processes, facet joints, the sacroiliac joint, iliac crests, and posterior superior iliac spines (tenderness); paravertebral muscles (tenderness, spasm); and lumbosacral vertebrae (step-offs or slippage).
- Assess range of motion. *Cervical spine*: flexion and extension, rotation, and lateral bending. *Thoracolumbosacral spine*: flexion and extension, rotation, and lateral bending.
- Perform special maneuver (if indicated): cervical radiculopathy (Spurling test).

Inspection. Inspect the patient's *posture* when entering the room, including the position of both the neck and trunk. Assess the patient for erect position of the head, neck, and back; for smooth and coordinated neck movement; and for ease of gait.

Neck stiffness can signal arthritis, muscle strain, or other underlying pathology that should be pursued. In some cases, headache may be present.

Drape or gown the patient to expose the entire back for complete inspection. If possible, the patient should be standing, with feet together and arms at the sides. The head should be midline in the same plane as the sacrum, and the shoulders and pelvis should be level.

Lateral deviation and rotation of the head are seen in torticollis, often from contraction of the sternocleidomastoid muscle.

Viewing the patient from behind, identify the following (Fig. 23-53):

- Spinous processes, usually more prominent at C7 and T1 and more evident on forward flexion
- Paravertebral muscles on either side of the midline
- Iliac crests (A line drawn above the posterior iliac crests should cross the spinous process of L4.)
- Posterior superior iliac spines, usually marked by skin dimples

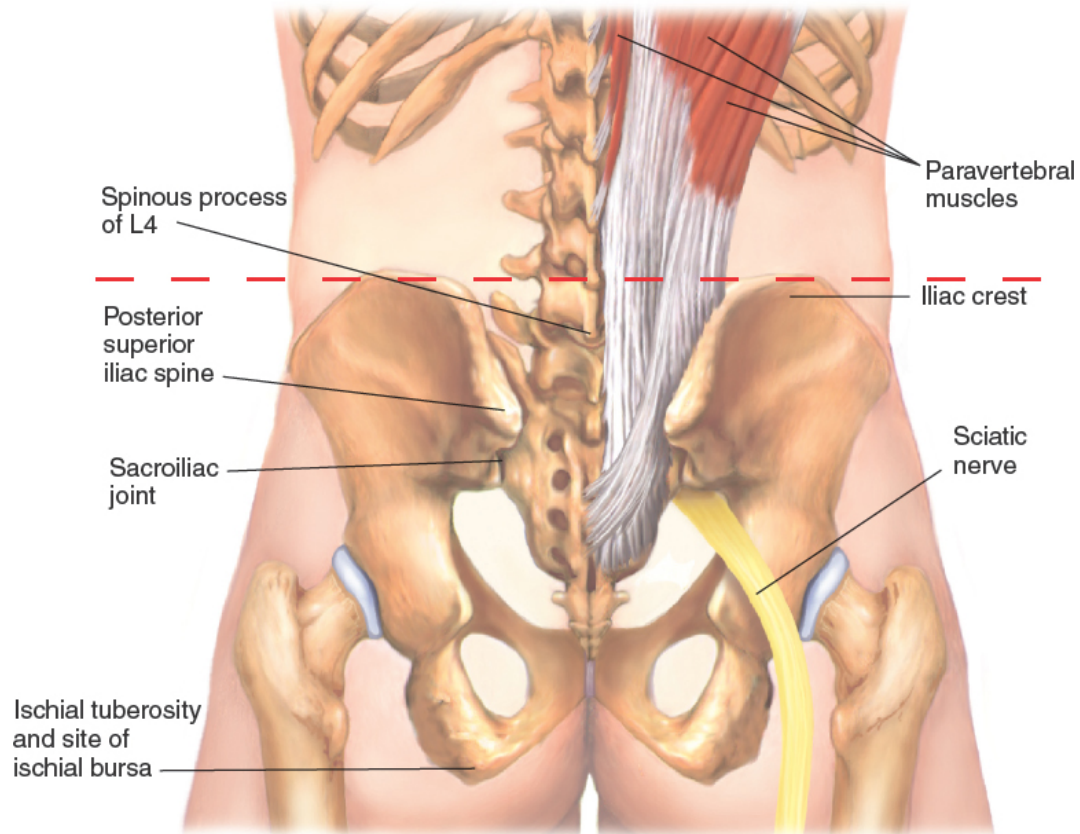

FIGURE 23-53. Anatomy of lower back.

Inspect the patient from the side and from behind. Evaluate the spinal curvatures and the features discussed in [Box 23-13](#). Note the curvatures' presence or absence. Also note any deviation of the spine from the midline. Observe any areas of abnormal prominence that may signal excessive curvature or underlying **scoliosis**.

Box 23-13. Inspection of the Vertebral Spine

View of Patient

From the Side

Inspect the cervical, thoracic, and lumbar curves.



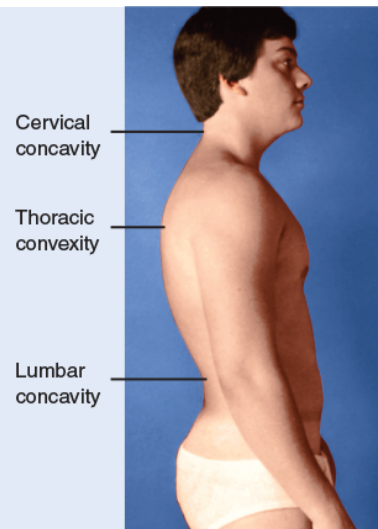

From Behind

Inspect the upright spinal column (an imaginary line should fall from C7 through the gluteal cleft).

Inspect the alignment of the shoulders, the iliac crests, and the skin creases below the buttocks (gluteal folds).



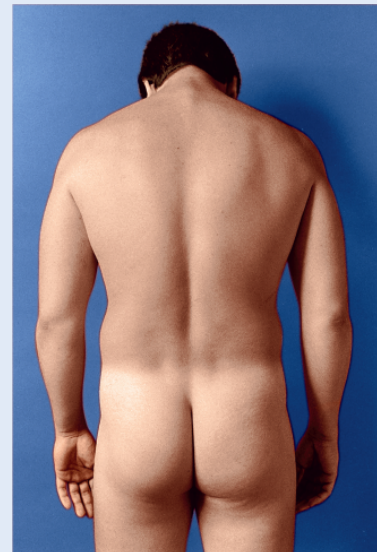

Inspect any skin markings, tags, or masses.

Increased thoracic kyphosis can occur with aging as the intervertebral discs lose height.

In scoliosis, lateral and rotatory curvature of the spine brings the head back to midline. Scoliosis often becomes evident during adolescence, before symptoms appear.

Unequal shoulder heights occur in scoliosis, the Sprengel deformity of the scapula from the attachment of an extra bone or band between the upper scapula and C7, and “winging” of the scapula from loss of long thoracic nerve innervation to the

serratus anterior muscle and contralateral weakness of the trapezius (see p. 788).

Unequal heights of the iliac crests, or pelvic tilt, occur in unequal leg lengths, scoliosis, and hip abduction or adduction. Check if unequal leg lengths disappear when a block is placed under the shorter limb. “Listing” of the trunk to one side is seen with a herniated lumbar disc.

Birthmarks, port-wine stains, hairy patches, and lipomas often overlie bony defects such as those found in spina bifida.

Café-au-lait spots (discolored patches of skin), skin tags, and fibrous tumors are common in neurofibromatosis.

Palpation. From a sitting or standing position, palpate the *spinous processes* of each vertebra with your thumb.

Vertebral tenderness raises concerns for fracture, dislocation, underlying infection, or arthritis.

In the neck, palpate the *facet joints* that lie between the cervical vertebrae 1 to 2 cm lateral to the spinous processes of C2 to C7. These joints lie deep to the trapezius muscle and may not be palpable unless the neck muscles are relaxed.

Tenderness at C1–C2 in RA is suspicious for possible subluxation and high cervical cord compression and warrants prompt additional assessment. Tenderness occurs in arthritis, especially at the facet joints between C5 and C6, but can also occur from tenderness of the overlying muscles.

Most commonly, though, tenderness in this area will indicate muscle or fascial tightness that may be related to poor posture, trauma (from cervical strain or “whiplash,” for example), excessive loading of muscles (sometimes seen in weight lifters), or underlying altered mechanics from diseases like OA.

In the lower lumbar area, palpate carefully for vertebral “step-offs” to see if one spinous process seems unusually prominent (or recessed) in relation to the one above it. Identify any tenderness.

Step-offs occur in *spondylolisthesis*, or forward slippage of one vertebra, which may compress the spinal cord.

Palpate over the *sacroiliac joint*, often identified by the dimple overlying the posterior superior iliac spine several centimeters from the midline at the level of the gluteal cleft.

Tenderness over the sacroiliac joint is common in sacroiliitis and ankylosing spondylitis.³⁸

Palpate the *paravertebral muscles* for tenderness and spasm. Muscles in spasm feel firm and knotted and may be visible.

Spasm occurs in degenerative and inflammatory muscle disorders, overuse, prolonged contraction from abnormal posture, and anxiety.

Palpate for tenderness in any other areas suggested by the patient's symptoms. Check for pain radiation into the buttocks, perineum, or legs.

Herniated intervertebral discs, most common at L5–S1 or L4–L5, may cause tenderness of the spinous processes, intervertebral joints, paravertebral muscles, sacrosciatic notch, and sciatic nerve (Fig. 23-53).

Assess all low back pain for possible *cauda equina compression*, the most serious cause of pain, due to risk of limb paralysis or bladder/bowel dysfunction.

See Table 23-4, Low Back Pain, pp. 828–829.

Range of Motion: Cervical Spine. The neck is the most mobile portion of the spine, remarkable for its seven vertebrae supporting the 10- to 15-lb head. *Flexion* and *extension* occur primarily between the skull and C1, the atlas. *Rotation* primarily occurs at C1–C2, the axis. Finally, *lateral bending* primarily occurs at C2–C7.

Limited ROM can be caused by stiffness from arthritis, pain from trauma, and muscle spasm.

Review the specific muscles responsible for each movement and their related patient instructions (Box 23-14). Pay close attention to which of these

movements, if any, reproduce your patient's symptoms, where those symptoms occur, and the characteristics of those symptoms.

Limited ROM generally signals underlying OA. However, sudden-onset limits in a patient's ROM generally warrant imaging, especially after trauma.

Assess for possible cervical cord or nerve root compression with any complaints or findings of neck, shoulder, or arm pain, numbness, or weakness. See [Table 23-3, Pains in the Neck](#), p. 827.

Box 23-14. Range of Motion of the Cervical Spine

Movement	Primary Muscles Affecting Movement	Patient Instructions
Flexion	Sternocleidomastoid, scalene, and prevertebral muscles	"Bring your chin to your chest."
Extension	Splenius capitis and cervicis and small intrinsic neck muscles	"Look up toward the ceiling."
Rotation	Sternocleidomastoid and small intrinsic neck muscles	"Look over one shoulder and then the other."
Lateral Bending	Scalenes and small intrinsic neck muscles	"Bring your ear to your shoulder."

Range of Motion: Thoracolumbosacral Spine. In [Box 23-15](#), note the muscles responsible for each movement and instructions to the patient.

Box 23-15. Range of Motion of the Thoracolumbosacral Spine

Movement	Primary Muscles Affecting Movement	Patient Instructions
	Psoas major, psoas minor, and quadratus lumborum; abdominal muscles attaching to the anterior vertebrae, such as the internal and external obliques and rectus abdominis	"Bend forward and try to touch your toes." Note the smoothness and symmetry of movement, the ROM, and the curve in the lumbar area. As flexion

Flexion



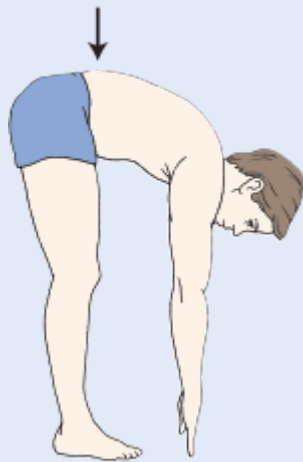

proceeds, the lumbar concavity should flatten out.

Extension



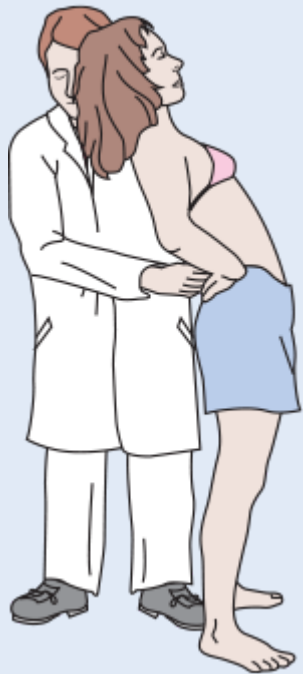

Deep intrinsic muscles of the back, such as the erector spinae, transversospinalis groups, iliocostalis, longissimus, and spinalis

“Bend back as far as possible.”

Support the patient by placing your hand on the posterior superior iliac spine, with your fingers pointing toward the midline.

Abdominal muscles and intrinsic muscles of the back

“Rotate from side to side.”

Face the patient and stabilize the patient’s pelvis by placing one hand on the patient’s hip and the other on the opposite shoulder.

Then rotate the trunk by pulling the shoulder anteriorly and then the hip posteriorly.

Rotation



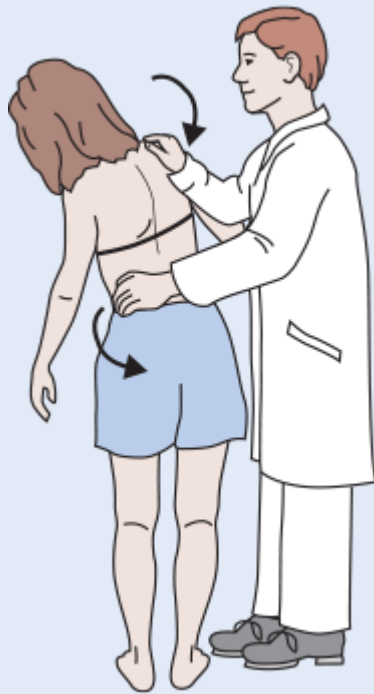

Repeat these maneuvers for the opposite side.

Lateral Bending



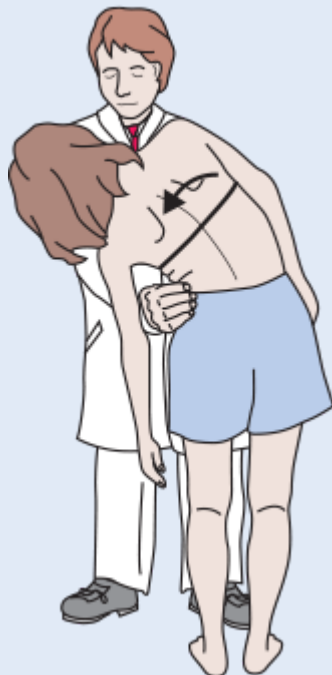

Abdominal muscles and intrinsic muscles of the back

"Bend to the side from the waist."

Stabilize the patient's pelvis by placing your hand on the patient's hip. Repeat for the opposite side.

Deformity of the thorax on forward bending, especially when the height of the scapulae is unequal, suggests scoliosis.

Persistence of lumbar lordosis suggests decreased ROM at the lumbar spine and suggests muscle spasm or ankylosing spondylitis.³⁸

Decreased spinal mobility is common in OA and ankylosing spondylitis. It can also result from guarding if the patient is anticipating pain and feels unable or unwilling to move into painful positions.

If these maneuvers provoke pain or tenderness, particularly with radiation into the leg, proceed to careful neurologic testing of the lower extremities.

Possible causes include OA of the lumbar spine or hips, strain or sprain of the paraspinal muscles in the lower back, lumbosacral nerve root compression, lumbosacral spinal cord compression, or mass lesion. Infection in the hip, rectum, or pelvis may also cause symptoms. See [Table 23-4](#), Low Back Pain, pp. 828–829.

It is also possible to assess the small facet joints of the spinal cord by having the patient rotate to one side and extend backward. If this reproduces the patient's pain, suspect underlying pathology of the facet joints.

See [Chapter 24](#), Nervous System, for the Straight Leg Raise Test, p. 893. Although helpful, this test is not pathognomonic of disc herniation.^{39–41}

Special Maneuver. To test for *cervical nerve root compression* (*Spurling test*) have the patient look over the shoulder and then up at the ceiling. Next, position yourself behind the patient and carefully apply downward pressure on the patient's head and check if the maneuver reproduces the neck pain with radiation to the same on the same side of the turned head ([Fig. 23-54](#)). Then use gentle traction following this test to release pressure.

The Spurling test is positive when the patient feels pain going down the arm on the same side the head is turned and indicates cervical nerve root involvement. Its sensitivity varies from moderate to high (38% to 97%), but it has a high specificity (89% to 100%).⁴²



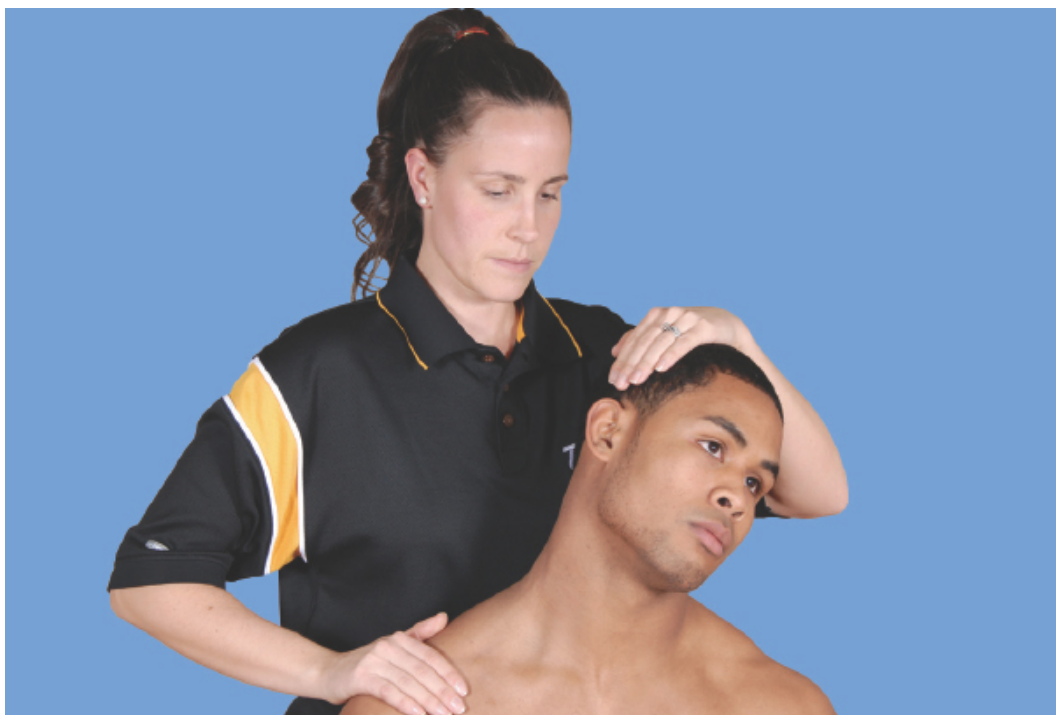

FIGURE 23-54. Positioning the patient's head and neck to test cervical nerve root compression (Spurling test). (From Anderson MK. *Foundations of Athletic Training: Prevention, Assessment, and Management*. 5th ed. Wolters Kluwer Health/Lippincott Williams & Wilkins; 2013, Fig. 11-22.)

Hip Joint

The hip joint is deeply embedded in the pelvis and is notable for its strength, stability, and wide ROM. The stability of the hip joint, essential for weight bearing, arises from the deep fit of the head of the femur into the acetabulum, its strong fibrous articular capsule, and the powerful muscles crossing the joint and inserting below the femoral head, providing leverage for movement of the femur.

The hip joint lies below the middle third of the inguinal ligament but in a deeper plane. It is a ball-and-socket joint. Note how the rounded head of the *femur* articulates with the cup-like cavity of the *acetabulum*. Because of its overlying muscles and depth, the hip joint is not readily palpable. Review the bones of the pelvis—the *ilium*, the *ischium*, and the *pubis*—and the connection inferiorly at the *symphysis pubis* and posteriorly with the *sacrum*. Recognize that the *acetabulum* is a confluence of all three bones of the pelvis.

On the *anterior surface of the hip*, locate the following bony structures (Fig. 23-55):

- Iliac crest at the level of L4
- Iliac tubercle
- Anterior superior iliac spine
- Greater trochanter
- Pubic tubercle
- Pubic symphysis

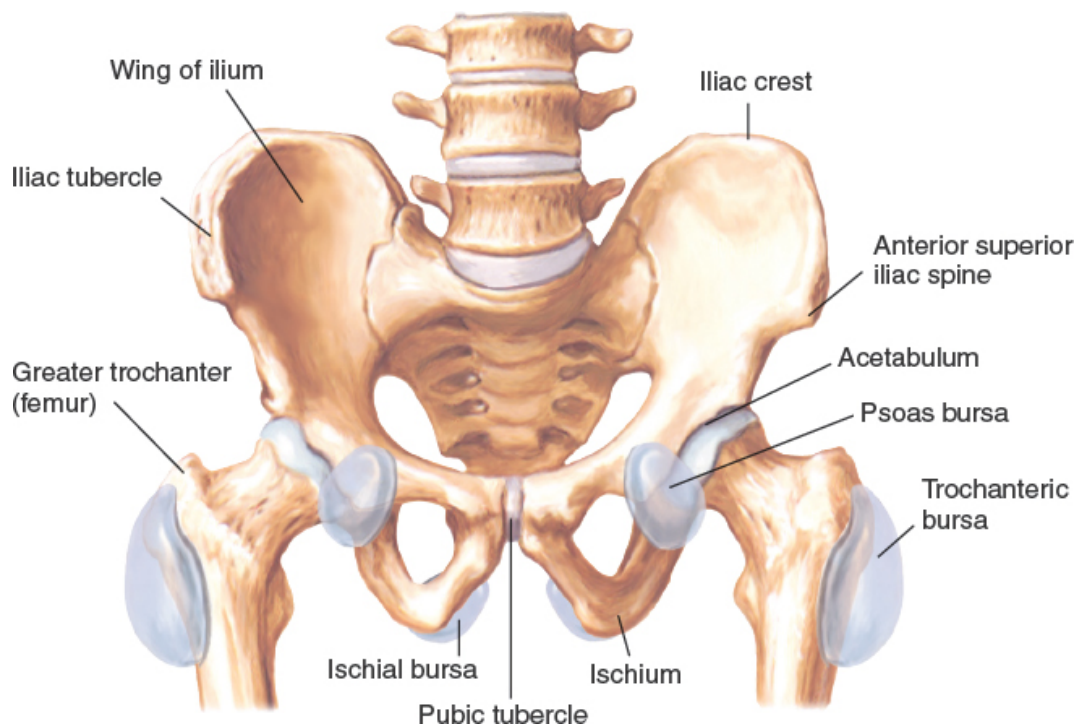

FIGURE 23-55. Anatomy of the pelvis, anterior view.

On the *posterior surface of the hip*, locate the following (Fig. 23-56):

- Posterior superior iliac spine at the level of S2
- Greater trochanter
- Ischial tuberosity

- Sacroiliac joint

The location of S2 is approximately at the level of the posterior superior iliac spines (red dashed line in Fig. 23-56).

Four powerful *muscle groups* move the hip. Picture these groups as you examine patients and remember that to move the femur or any bone in a given direction, the muscle must cross the joint line.

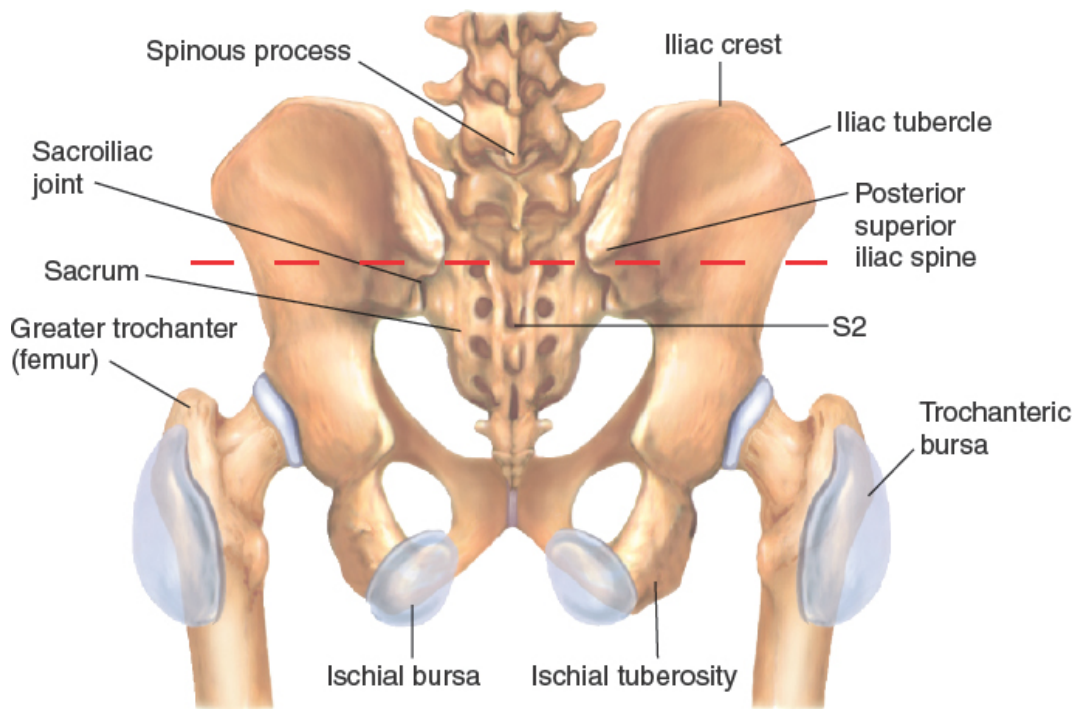

FIGURE 23-56. Anatomy of the pelvis, posterior view.

The *flexor group* lies anteriorly and flexes the hip (Fig. 23-57). The primary hip flexor is the *iliopsoas*, a confluence of the *iliacus* and *psoas* muscles that originate at the iliac crest and on the lumbar spine, respectively, and extend to the lesser trochanter.



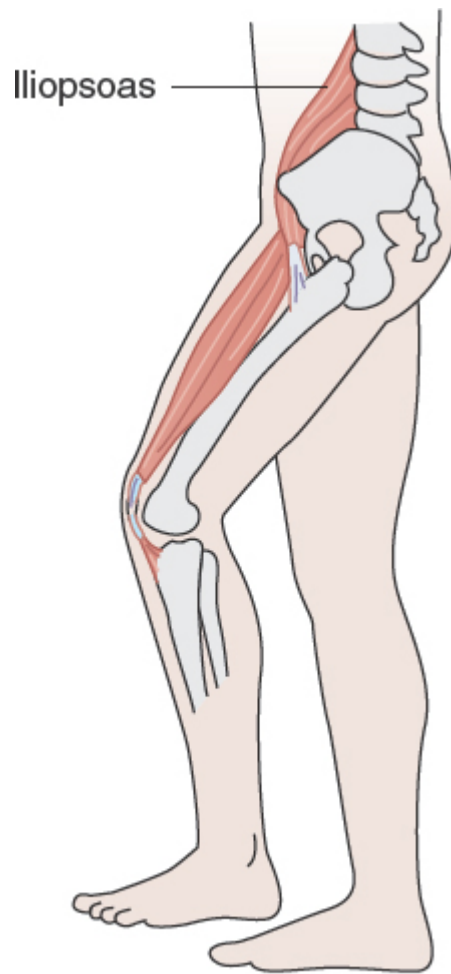

Flexor Group

FIGURE 23-57. Flexor muscle group of the hip.

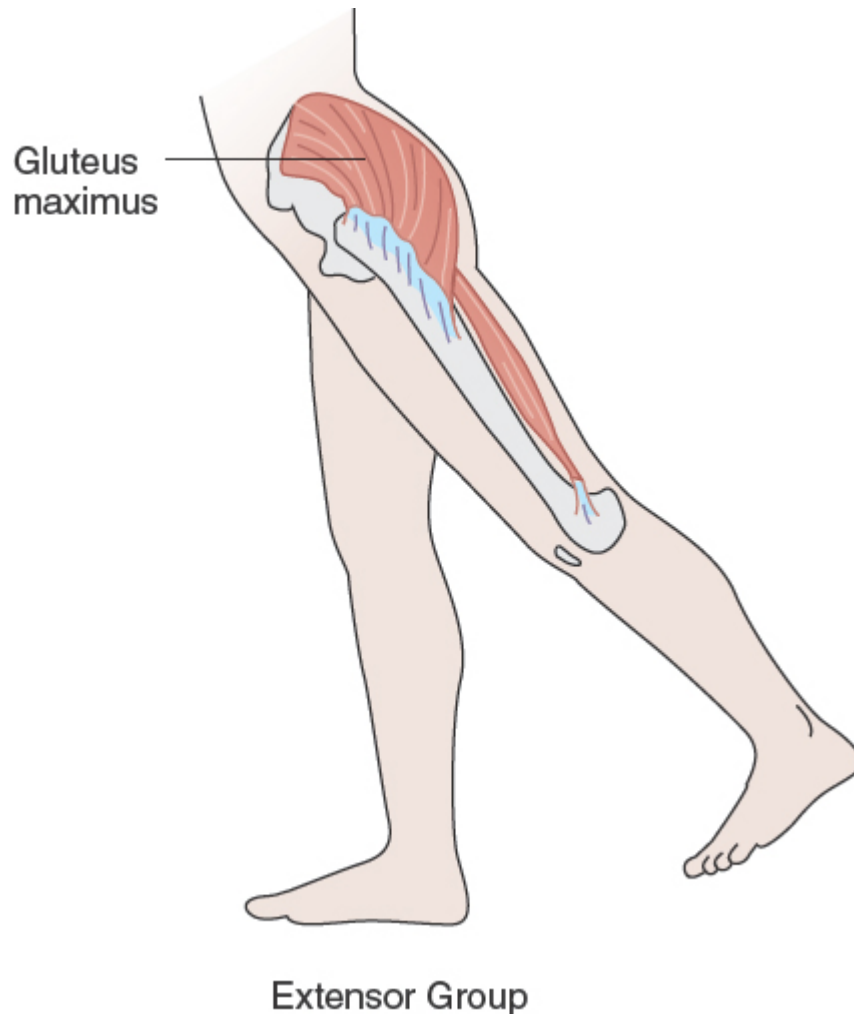

FIGURE 23-58. Extensor muscle group of the hip.

The *extensor group* lies posteriorly and extends the thigh (Fig. 23-58). The *gluteus maximus* is the primary extensor of the hip. It forms a band crossing from its origin along the medial pelvis to its insertion below the trochanter. The *hamstring muscles*, *adductor magnus*, and *gluteus medius* can also assist with hip extension.

The *adductor group* is medial and pulls the thigh toward the body (Fig. 23-59). The muscles in this group arise from the rami of the pubis and ischium and insert on the posteromedial aspect of the femur.

The *abductor group* is lateral and extends from the iliac crest to the greater trochanter, pulling the thigh away from the body (Fig. 23-60). This group

includes the *gluteus medius* and *minimus*. These muscles help stabilize the pelvis during the stance phase of gait.



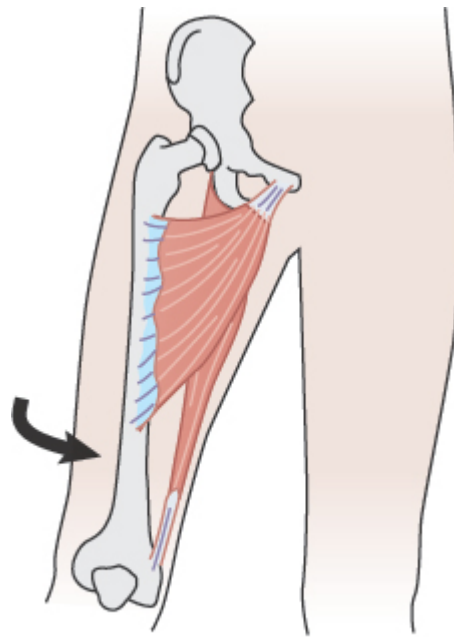

Adductor Group

FIGURE 23-59. Adductor muscle group of the hip.



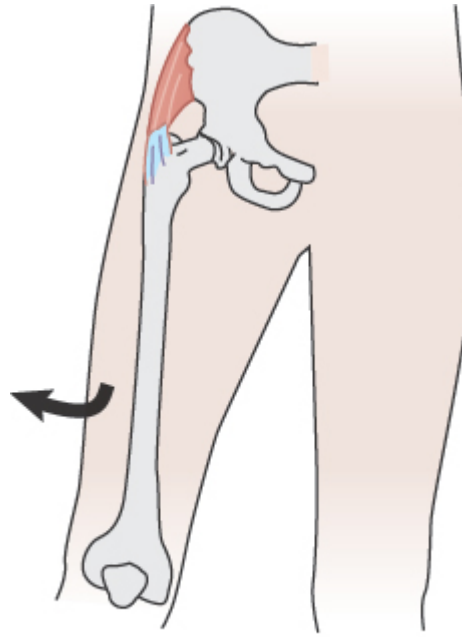

Abductor Group

FIGURE 23-60. Abductor muscle group of the hip.

A strong, dense *articular capsule*, extending from the acetabulum to the femoral neck, encases and strengthens the hip joint. The capsule is reinforced by three overlying ligaments and lined with synovial membrane.

There are three principal bursae at the hip. Anterior to the joint is the *psoas bursa* (also termed *iliopectineal* or *iliopsoas bursa*), overlying the articular capsule and the psoas muscle. Next, find the bony prominence lateral to the hip joint called the *greater trochanter* of the femur. The large multilocular *trochanteric bursa* lies on its posterolateral surface. The *ischial* (or *ischogluteal*) *bursa*, not always present, lies under the *ischial tuberosity*, and helps to accommodate the weight of the sitting position. Note its proximity to the sciatic nerve, as shown in [Figure 23-64](#).

Techniques of Examination

Key Components of the Hip Joint Examination

- Inspect gait (stance, swing, base width, pelvis shift, stride length, knee flexion) and inspect the lumbar spine (lordosis, spasm), legs (length symmetry), and anterior and posterior hip (atrophy, bruising).
- Palpate *anterior landmarks*: iliac crest, iliac tubercle, anterior–superior iliac spine, greater trochanter of femur, and the pubic tubercle. Palpate *posterior landmarks*: posterior–superior iliac spine, greater trochanter laterally, ischial tuberosity, and the sacroiliac joint. Palpate the inguinal ligament (bulges, nodes, tenderness), psoas bursa, trochanteric bursa, and ischiogluteal bursa (tenderness).
- Assess range of motion: flexion and extension, abduction and adduction, and internal and external rotations.
- Perform special maneuvers (if indicated): groin strain (FABER or Patrick test) and flexion deformity (Kendall or Thomas test).

Inspection. Inspection of the hip begins with careful observation of the patient's gait when entering the room.

Observe the two phases of gait:

- *Stance*—when the foot is on the ground and bears weight (60% of the normal gait cycle) (Fig. 23-61)

Most hip problems appear during the weight-bearing stance phase.



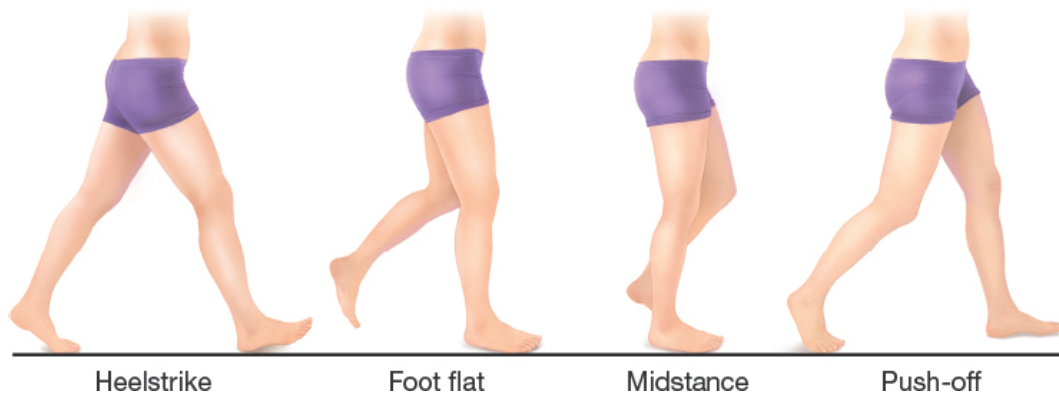

FIGURE 23-61. Stance phase of gait.

- *Swing*—when the foot moves forward and does not bear weight (40% of the normal gait cycle)

Inspect the gait for the width of the base, the shift of the pelvis, length of the stride, and flexion of the knee (Fig. 23-62). The width of the base should be 2 to 4 in from heel to heel. Normal gait has a smooth, continuous rhythm, achieved in part by contraction of the abductors of the weight-bearing limb. Abductor contraction stabilizes the pelvis and helps maintain balance by preventing the opposite hip from dropping during single stance. The knee should be slightly flexed throughout the stance phase, except when the heel strikes the ground to counteract motion at the ankle and during toe off just prior to starting swing phase.



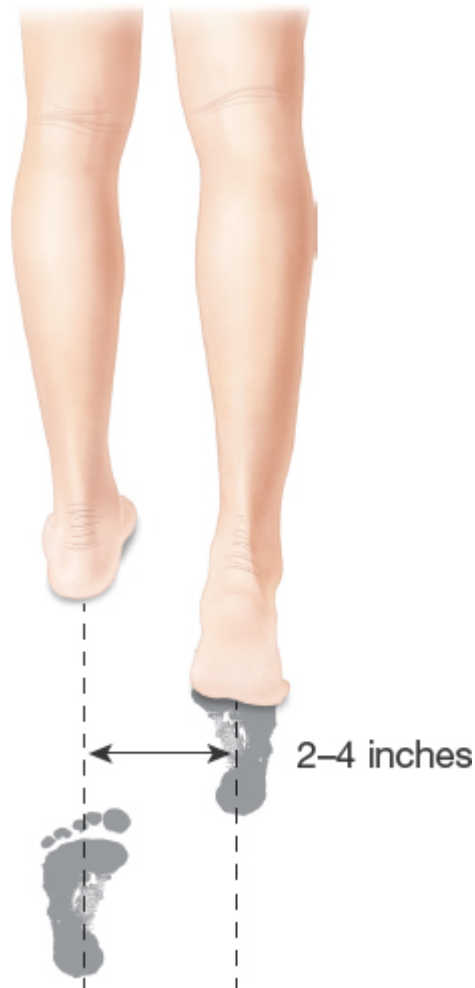

FIGURE 23-62. Inspecting the width of the base while ambulating.

A wide base suggests poor balance, which can result from lower extremity weakness, cerebellar disorders or osteoarthritis among other causes. Pain during weight bearing or examiner strike on the heel occurs in femoral neck stress fractures.^{43,44}

Abductor weakness, arthritis, unequal leg lengths, or chronic hip subluxation can cause the pelvis to drop on the opposite side and produce what appears to be a *waddling gait* also known as a *Trendelenburg gait*.

Lack of knee flexion or foot dorsiflexion makes the leg functionally longer and interrupts the smooth pattern of gait. The usual adaptation to this is circumduction of the longer leg (swinging the leg out to the side), but you may also observe

vaulting (standing up on the toes of the stance phase foot during swing phase on the affected side to provide greater clearance).

Inspect the lumbar portion of the spine for the degree of lordosis.

Loss of lordosis can occur with paravertebral spasm, whereas excess lordosis may indicate a flexion deformity of the hip, spondylolisthesis, or compensation for altered center of gravity as seen in those who are obese or in those with severe kyphosis.

With the patient supine, assess the length of the legs for symmetry. (To measure leg length, see Special Techniques, p. 809.)

Leg shortening, and external rotation are common in hip fracture.

Inspect the anterior and posterior surfaces of the hip for any areas of muscle atrophy or bruising. The joint is too deeply situated to detect swelling.

Palpation. Palpate the surface landmarks of the hip anteriorly and posteriorly. Palpate structures as follows.

Anterior Landmarks. Identify the *iliac crest* at the upper margin of the pelvis at the level of L4. Follow the downward anterior curve and locate the *iliac tubercle*, marking the widest point of the crest. Continue tracking downward to the *anterior–superior iliac spine*. Place your thumbs on the anterior–superior spines and move your fingers downward and laterally from the iliac tubercles to the *greater trochanter* of the femur. Then move your thumbs medially and obliquely to the *pubic tubercle*, which lies at the same level as the greater trochanter.

Posterior Landmarks. Palpate the *posterior–superior iliac spine* directly underneath the visible dimples just above the buttocks (these may be difficult to find in overweight or obese patients). Placing your left thumb and index finger over the posterior superior iliac spine, next locate the *greater trochanter* laterally with your fingers at the level of the gluteal fold and place your thumb medially on the *ischial tuberosity*. The *sacroiliac joint* is not always palpable but may be tender. Note that an imaginary line along the posterior–superior iliac spines crosses the joint at S2 as shown in [Figure 23-56](#).

Sacroiliac joint tenderness suggests sacroiliitis.

With the patient supine, ask the patient to place the heel of the leg being examined on the opposite knee. Then palpate along the *inguinal ligament*, which extends from the anterior–superior iliac spine to the pubic tubercle (Fig. 23-63).

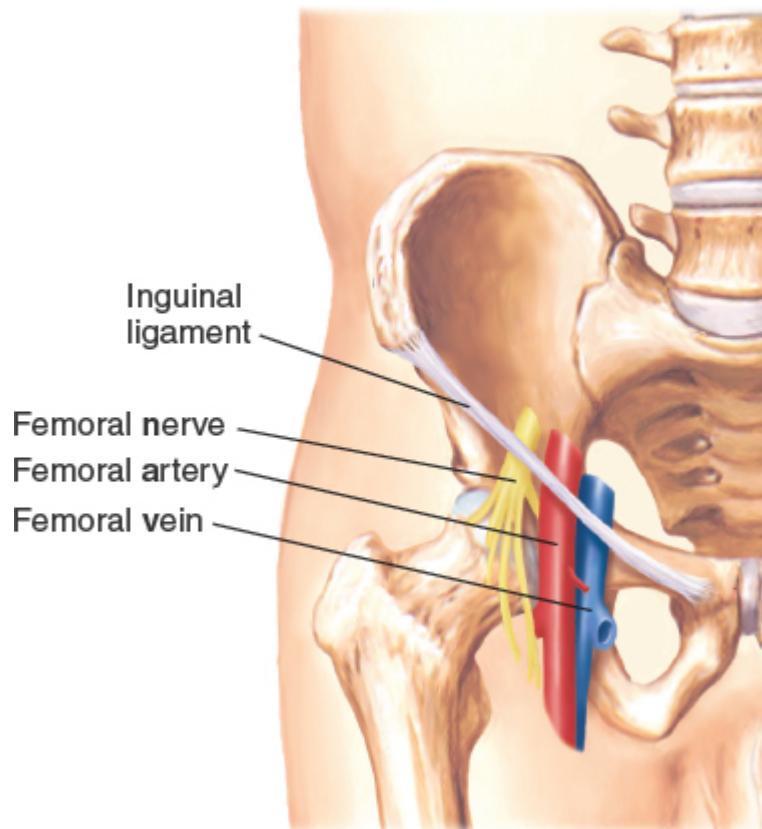

FIGURE 23-63. The inguinal ligament and N-A-V-E-L.

Bulges along the ligament suggest an inguinal hernia or, at times, an aneurysm, although these may be difficult to palpation unless they are significant.

Enlarged lymph nodes point to infection in the pelvis or lower extremity.

Causes of groin tenderness may include tendonitis/tendinopathy of the adductor or iliopsoas tendons, pubic symphysitis, femoral

or inguinal hernias, synovitis of the hip joint, arthritis, bursitis, or possible psoas abscess.

Focal tenderness over the trochanter indicates greater trochanteric pain syndrome, which is rarely caused by bursitis and may indicate tendinopathy of the gluteus medius. Tenderness over the posterolateral surface of the greater trochanter occurs in localized tendinitis, muscle spasm from referred hip pain, and iliotibial band tendinitis.

The femoral nerve, artery, and vein bisect the overlying inguinal ligament with lymph nodes lying medially. The mnemonic **NAVEL** may help you remember the lateral-to-medial sequence of Nerve–Artery–Vein–Empty space–Lymph node.

Anterior or inguinal pain, typically deep within the hip joint and radiating to the knee, points to intraarticular pathology. Pain radiating to the buttocks or posterior trochanteric region points to extraarticular causes.⁴²

Intraarticular causes include OA, osteonecrosis of the femoral head, femoroacetabular impingement, acetabular labral tears, and femoral neck stress fracture. Extraarticular causes include muscle strain or tendinopathy of the gluteus medius or iliopsoas tendons, sacroiliac disorders, and lumbar radiculopathy.^{43–45}

If the hip is painful, palpate the *psoas bursa* underneath the inguinal ligament. With the patient resting on one side and the hip flexed and internally rotated, palpate the *trochanteric bursa* lying over the greater trochanter (Fig. 23-64). Be aware that this bursa is rarely inflamed, and pain in this area is often secondary to injury to tendinous structures in the area. Normally, the *ischio gluteal bursa*, over the ischial tuberosity, is not palpable unless inflamed (Fig. 23-65).

Look for tenderness in *ischio gluteal bursitis* or “weaver’s bottom”; because of the adjacent sciatic nerve, this may mimic sciatica.

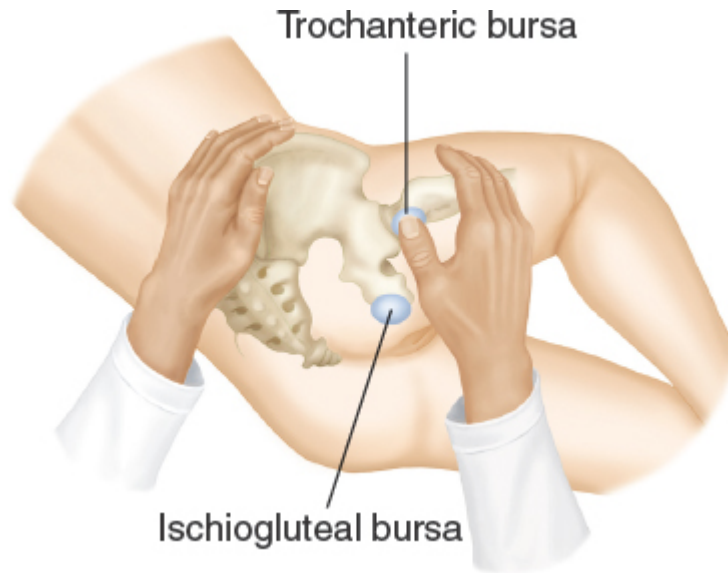

FIGURE 23-64. Palpating the trochanteric bursa.

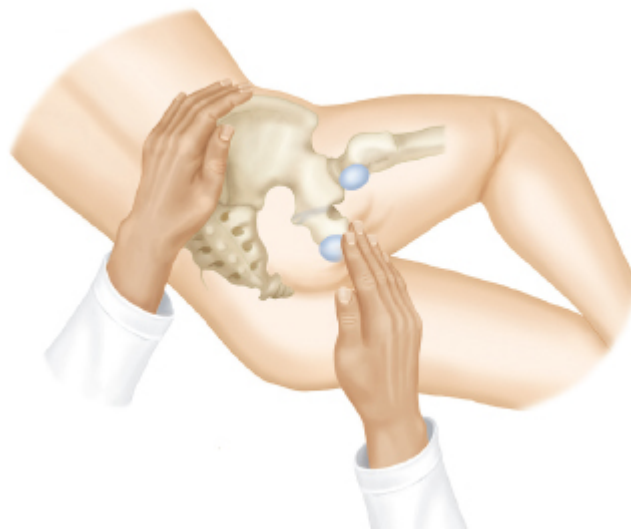

FIGURE 23-65. Palpating the ischiogluteal bursa.

Range of Motion. Assess hip ROM and the specific muscles responsible for each movement. Review the instructions to the patient ([Box 23-16](#)). Normal values for hip *flexion*, *abduction*, and *adduction* are 120°, 45°, and 20°, respectively.

Box 23-16. Range of Motion of the Hip Joint

Hip	Primary Muscles Affecting Movement	Patient Instructions
-----	------------------------------------	----------------------

Movement		
Flexion	Iliopsoas and rectus femoris (especially when knee is in extension)	"Bring your knee to your chest and pull it against your abdomen."
Extension	Gluteus maximus, gluteus medius, adductor magnus, and hamstrings (especially when knee is in extension)	"Lie face down, then bend your knee and lift it up." OR "Lying flat, move your lower leg away from the midline and down over the side of the table."
Abduction	Gluteus medius and minimus, tensor fascia latae (TFL)	"Lying flat, move your lower leg away from the midline."
Adduction	Adductor brevis, adductor longus, adductor magnus, pectineus, and gracilis	"Lying flat, bend your knee and move your lower leg toward the midline."
External Rotation	Internal and external obturators, quadratus femoris, and superior and inferior gemelli	"Lying flat, bend your knee and turn your lower leg and foot across the midline."
Internal Rotation	Gluteus medius and minimus, TFL, and some assistance from the adductors	"Lying flat, bend your knee and turn your lower leg and foot away from the midline."

Flexion. With the patient supine, place your hand under the patient's lumbar spine. Ask the patient to bend each knee in turn up to the chest and pull it firmly against the abdomen (Fig. 23-66). Note that the hip can flex further when the knee is flexed because the hamstrings are relaxed. When the back touches your hand, indicating normal flattening of the lumbar lordosis, further flexion must arise from the hip joint itself. As the thigh is held against the abdomen, inspect the degree of flexion at the hip and knee.

Flexion deformity may be masked by an increase, rather than flattening, in lumbar lordosis and an anterior pelvic tilt as the patient extends the spine to compensate; see p. 800.



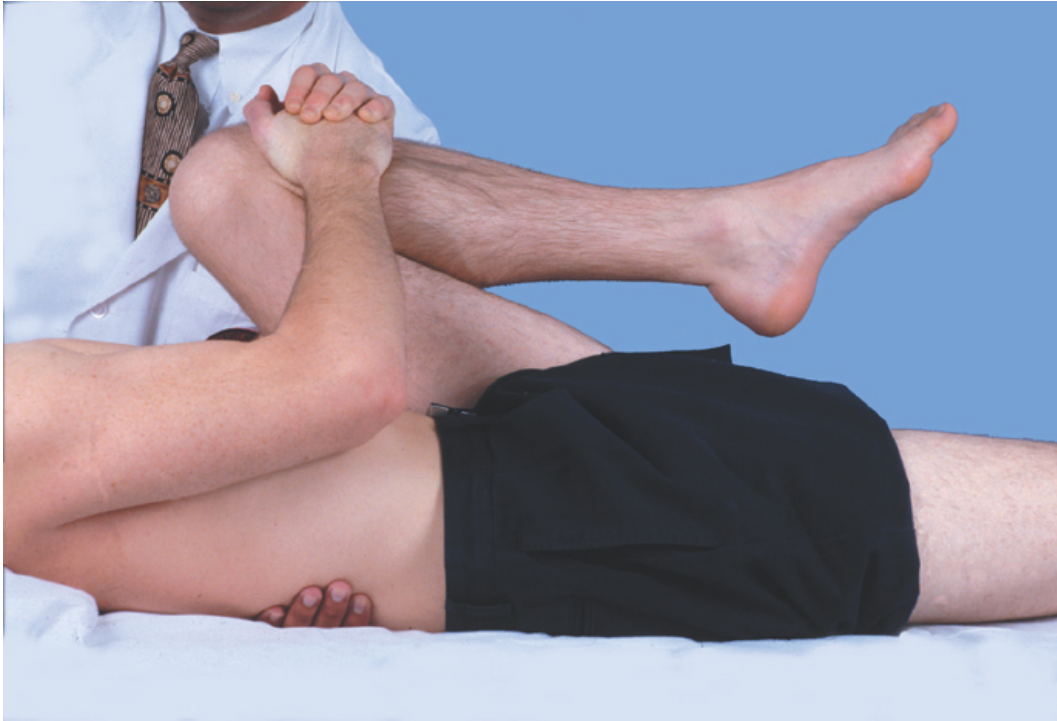

FIGURE 23-66. Testing hip flexion with flattening of lumbar lordosis against examiner's hand.

Extension. With the patient lying face down, extend the thigh toward you in a posterior direction. Alternatively, carefully position the supine patient near the edge of the table and extend the leg posteriorly.

Abduction. Stabilize the pelvis by pressing down on the opposite anterior–superior iliac spine with one hand. With the other hand, grasp the ankle and abduct the extended leg until you feel the iliac spine move (Fig. 23-67). This movement marks the limit of hip abduction.

Restricted abduction and internal and external rotation are common in hip OA. The LR for resisted external rotation due to pain is as high as 32.6.^{10,46} In general, pain with internal and external rotation signals pathology within the hip joint (intraarticular) since these movements result from significant movement of the femoral head against the acetabulum.



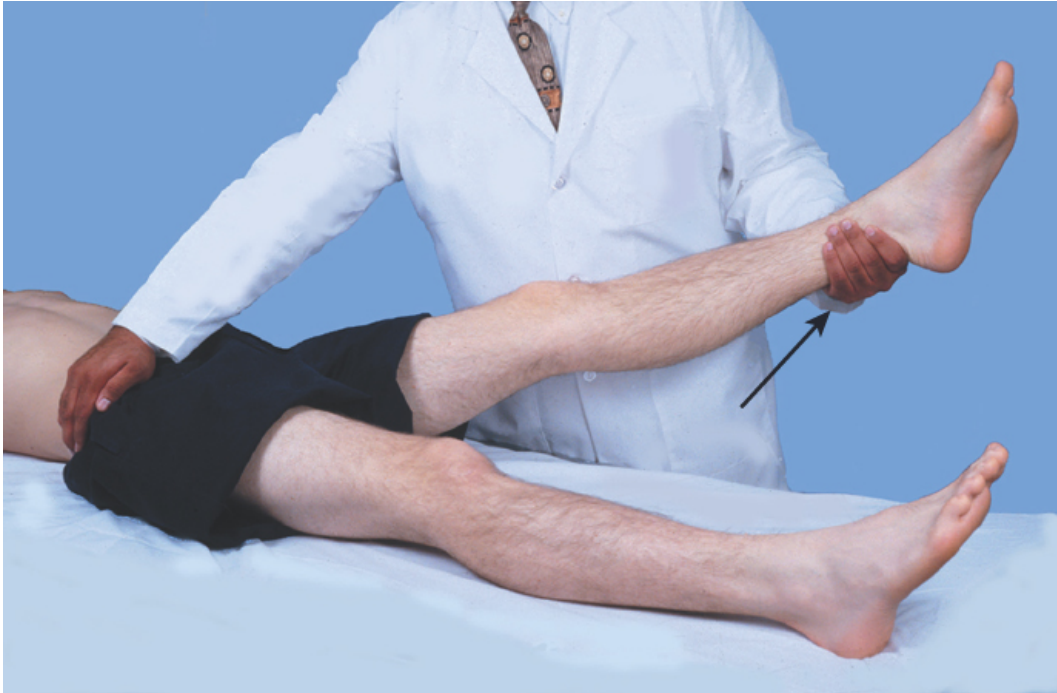

FIGURE 23-67. Testing left hip abduction.

Adduction. With the patient supine, stabilize the pelvis, hold one ankle, and move the leg medially across the body and over the opposite extremity (Fig. 23-68).



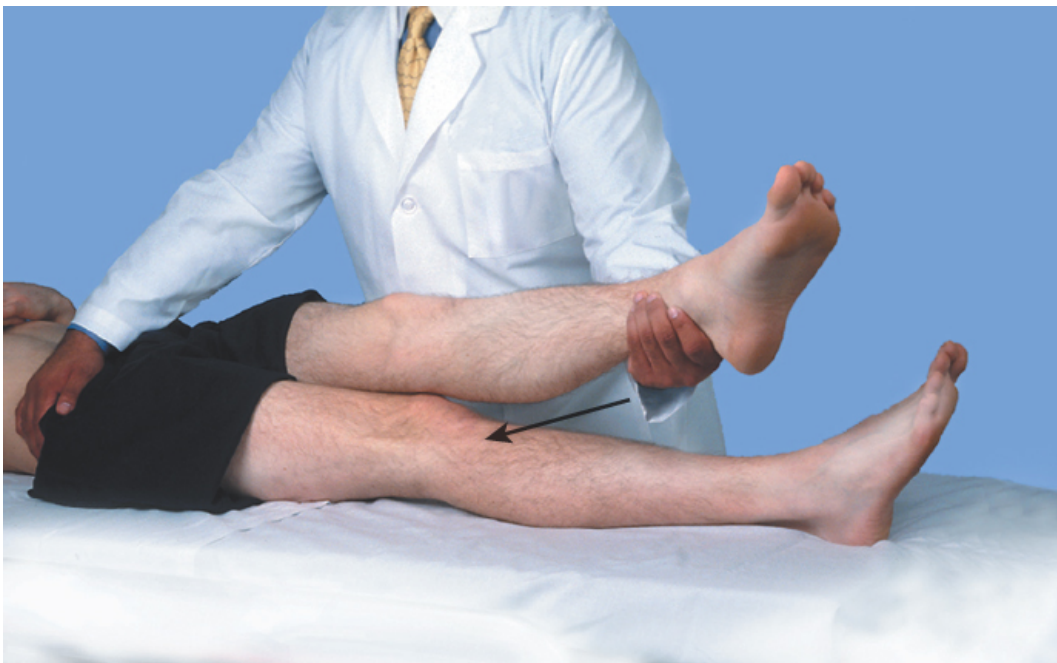

FIGURE 23-68. Testing left hip adduction.

External and Internal Rotation. Flex the leg to 90° at hip and knee, stabilize the thigh with one hand, grasp the ankle with the other, and swing the lower leg—*medially for external rotation at the hip* (Fig. 23-69) and *laterally for internal rotation*. Although confusing at first, it is the motion of the head of the femur in the acetabulum that identifies these movements.



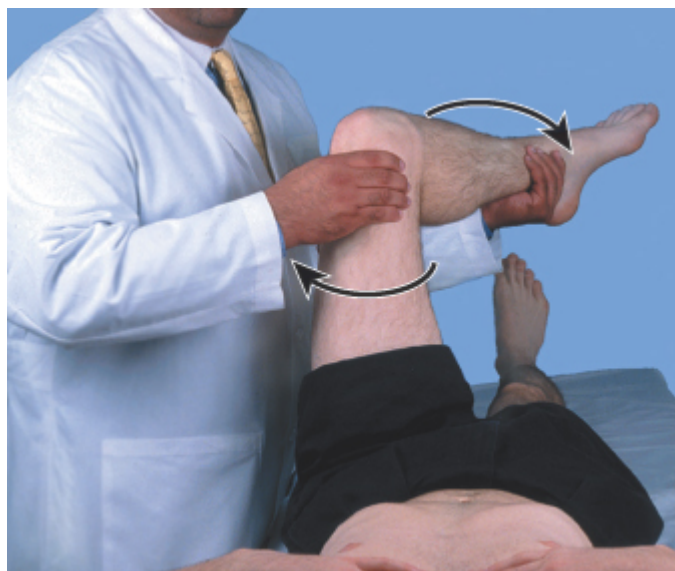

FIGURE 23-69. Testing external rotation of the left hip.

Pain with maximal flexion and adduction and internal rotation or with abduction and external rotation with full extension can signal acetabular labral tear or femoroacetabular impingement.^{43,44}

Special Maneuvers. Often, the examiner must assist the patient with movements of the hip.

Meta-analyses suggest that no single test discriminates specific hip pathology.^{43,44,47}

Test for Groin Strain. When groin strain is suspected due to a sudden forced abduction of the hip from sports injury that requires lateral movements or pivoting, you may test for reproducible pain with the *FABER* (*Flexion, ABduction, External Rotation*) or *Patrick test*. With the patient supine, position the leg into 90° of flexion and externally rotate and abduct it so that

the ipsilateral ankle rests distal to the knee of the contralateral leg (Fig. 23-70).

A positive test is pain elicited with resisted adduction, which may indicate pathology of the hip or sacroiliac joint.



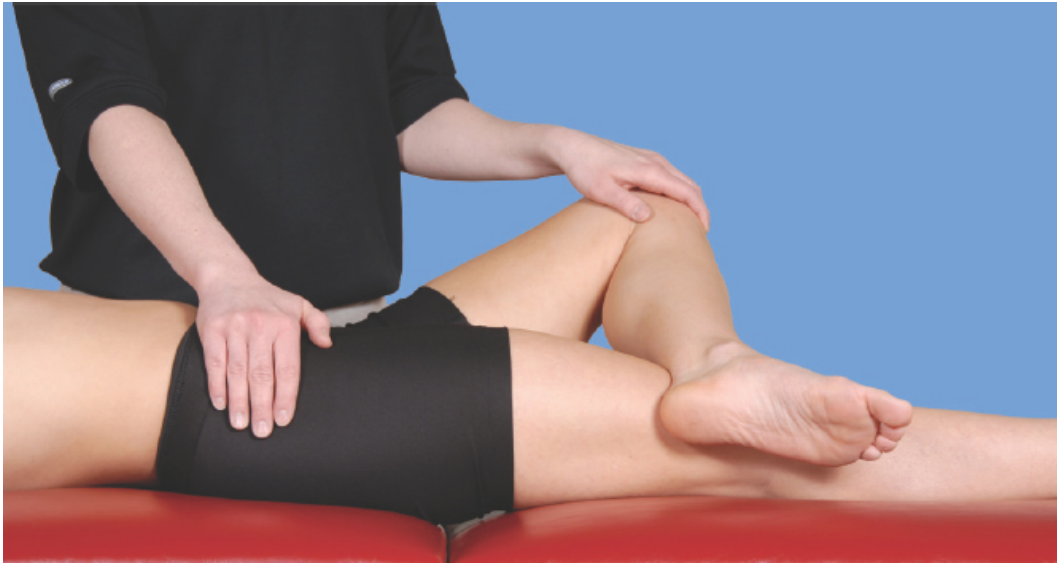

FIGURE 23-70. Testing for groin strain (FABER or Patrick test). (From Anderson MK. *Foundations of Athletic Training: Prevention, Assessment, and Management*. 6th ed. Wolters Kluwer; 2017, Fig. 16-19.)

Test for Hip Flexion Deformity. This can be tested using the *Kendall test*. Start with the patient in the sitting position with the patient's thighs half off the examining table. Then, ask the patient to lie down and flex the uninvolved leg toward the chest and hold just enough to flatten the lower back on the table. The other knee should be at the edge of the table with the knee free to flex. Normally, with the low back and sacrum flat on the table, the posterior thigh should touch the table, and the knee passively flexes.



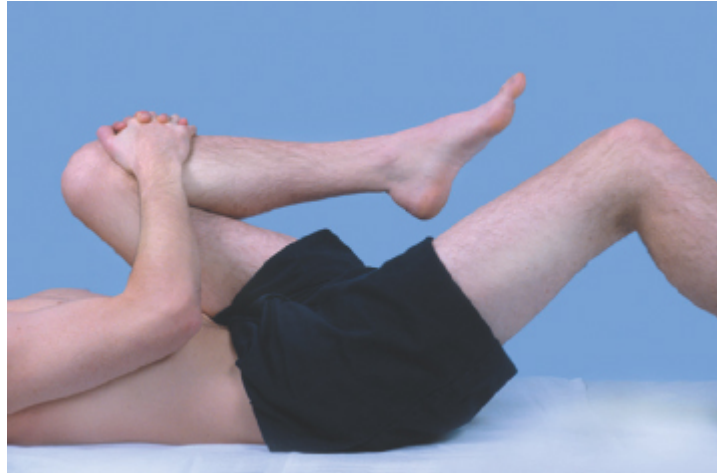

FIGURE 23-71. Positive flexion deformity of right hip (Kendall test).

When flexion deformity of the hip is present, the affected hip will rise off the table as the opposite hip is flexed. This is because the affected hip does not allow full hip extension and cannot maintain contact with the table as a result (Fig. 23-71).

When the leg flexed over the end of the table extends beyond 90°, it suggests rectus femoris shortening. If the extended leg is able to flex to 90° or more, but the thigh remains off the table, the test is suggestive for iliopsoas tightness.

Knee Joint

The knee joint is the largest joint in the body. It is a hinge joint involving three bones: the *femur*, the *tibia*, and the *patella* (or *knee cap*), with three articular surfaces, two between the femur and the tibia and one between the femur and the patella. Note how the two rounded condyles of the femur rest on the relatively flat *tibial plateau*.

There is no inherent stability in the knee joint itself, making it dependent on a complex of ligaments and tendons to hold the articulating femur and tibia in place. This feature, in addition to the lever action of the femur on the tibia and the lack of padding from overlying fat or muscle, can predispose the knee to injury.

Learn the bony landmarks in and around the knee. These will guide your examination of this complicated joint (Fig. 23-72).

- Medial surface: Identify the *adductor tubercle*, the *medial epicondyle* of the femur, and the *medial condyle* of the tibia.
- Anterior surface: Identify the *patella*, which rests on the anterior articulating surface of the femur midway between the epicondyles, embedded in the tendon of the quadriceps muscle. This tendon continues below the knee joint as the *patellar tendon*, which inserts distally on the *tibial tuberosity*.
- Lateral surface: Find the *lateral epicondyle* of the femur, the *lateral condyle* of the tibia, and the head of the *fibula*.

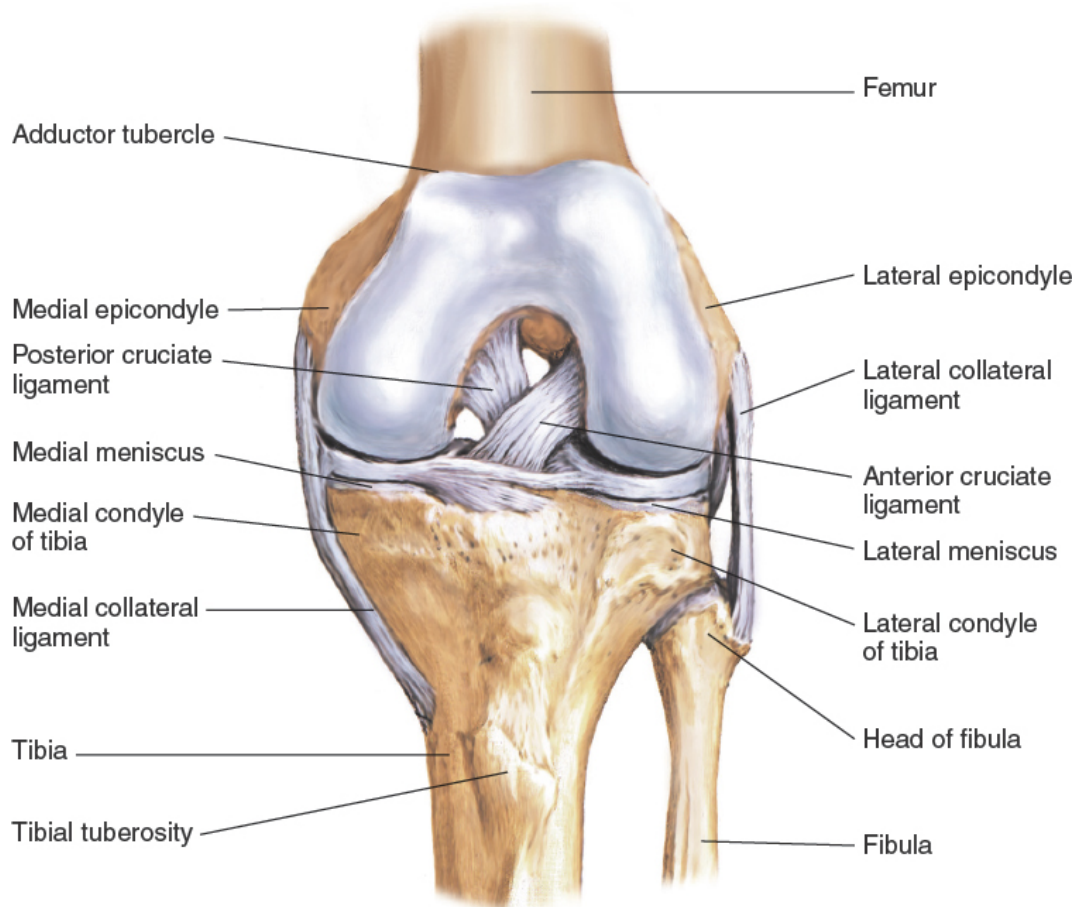

FIGURE 23-72. Anatomy of the left knee, anterior view.

Two condylar *tibiofemoral joints* are formed by the convex curves of the medial and lateral condyles of the femur as they articulate with the concave condyles of the tibia. The third articular surface is the *patellofemoral joint*. The patella slides on the groove of the anterior aspect of the distal femur, called the *trochlear groove*, during flexion and extension of the knee.

Problems with patellar tracking, for example, in patients with shallower grooves can lead to arthritis, anterior knee pain, and patellar dislocation in severe cases.

Powerful *muscle groups* move and support the knee. It is important to remember that both of these muscle groups also have components that cross the hip joint and so act to flex and extend the hip as mentioned in the last section.

- *Quadriceps femoris* is made up of four muscle bellies that extend the knee and cover the anterior, medial, and lateral aspects of the thigh (Fig. 23-73).

In women, quadriceps contraction often exerts a more lateral pull (Q angle) that alters patellar tracking, contributing to anterior knee pain.

- *Hamstring muscles* lie on the posterior aspect of the thigh and flex the knee (Fig. 23-74).

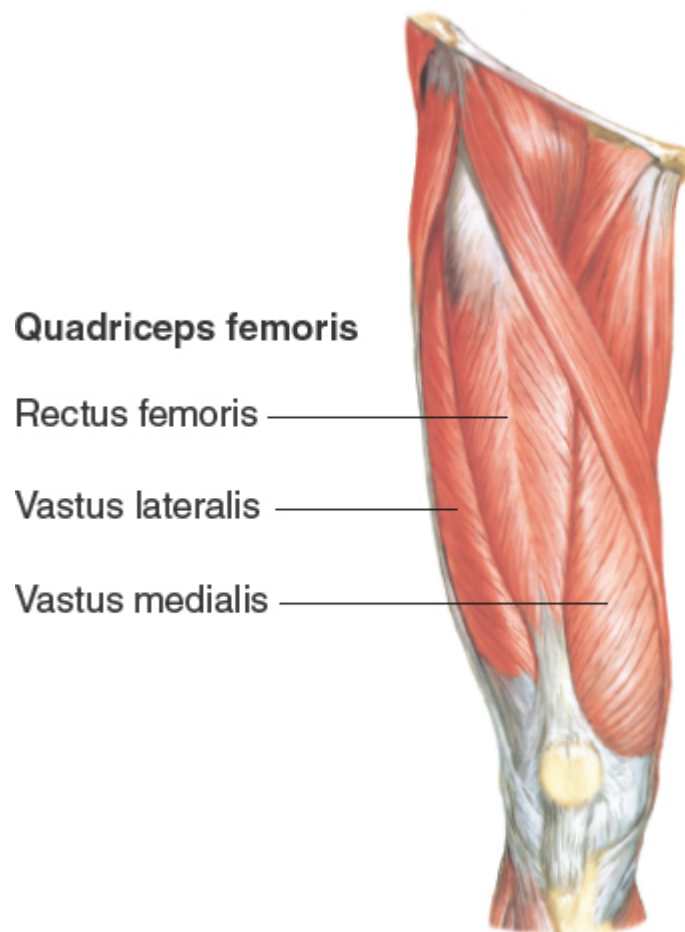

FIGURE 23-73. Quadriceps femoris—anterior view of right lower extremity.

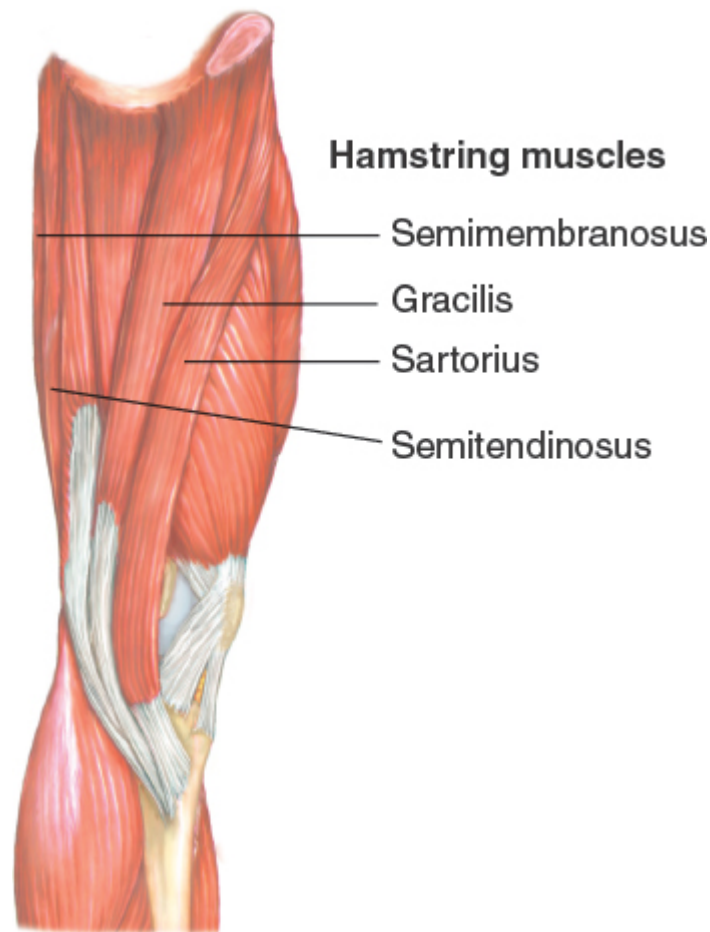

FIGURE 23-74. Hamstring muscles—posterior view of right lower extremity.

The menisci and two important pairs of ligaments, the collaterals and the cruciates, are crucial to stability of the knee. Learn the location of these structures (Fig. 23-75; also see Fig. 23-72).

- *Medial and lateral menisci* cushion the action of the femur on the tibia. These crescent-shaped fibrocartilaginous discs add a cup-like surface to the relatively flat tibial plateau. They are often difficult to specifically palpate.
- *Medial collateral ligament (MCL)*, not easily palpable because of its broad and flat shape, is a ligament connecting the medial femoral epicondyle to the medial condyle of the tibia. The medial portion of the MCL also attaches to the medial meniscus.

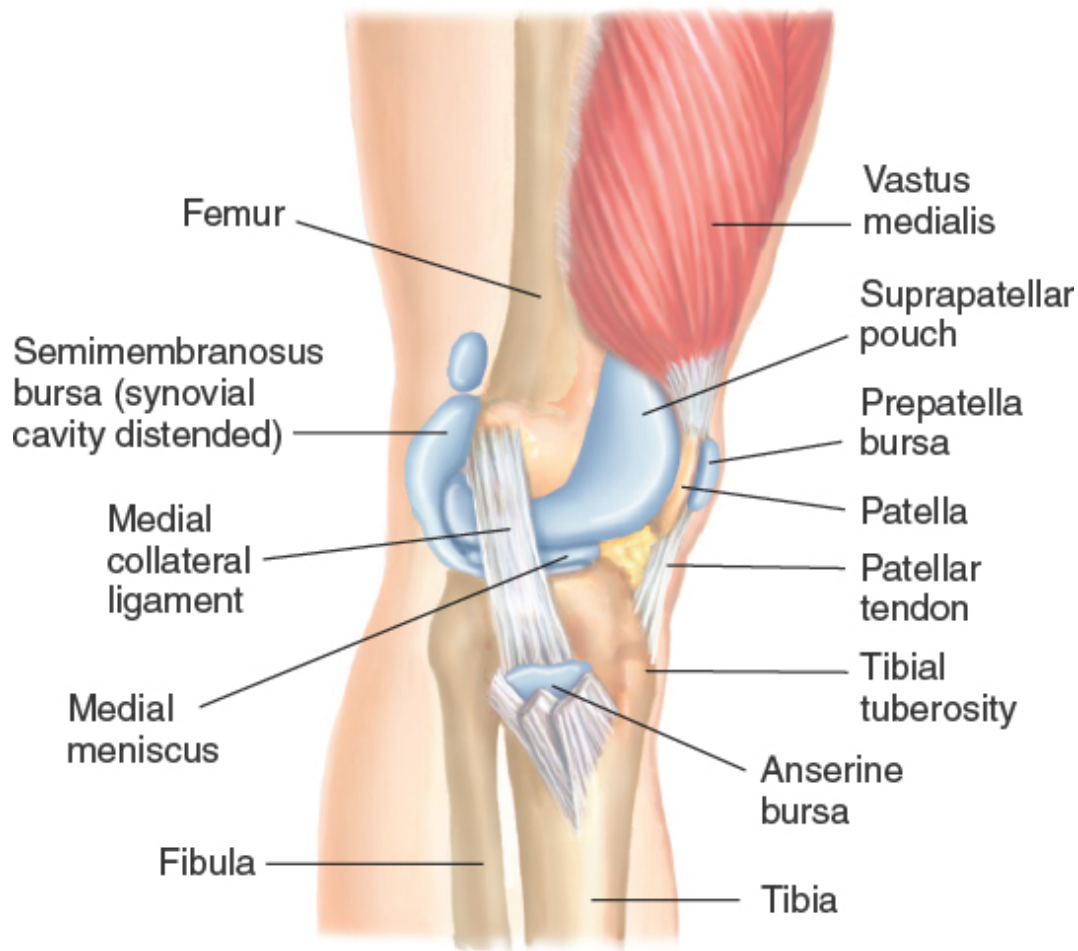

FIGURE 23-75. Menisci and ligaments of the left knee—medial view.

- *Lateral collateral ligament (LCL)* connects the lateral femoral epicondyle and the head of the fibula. The MCL and LCL provide medial and lateral stability to the knee joint.
- *Anterior cruciate ligament (ACL)* crosses obliquely from the anterior medial tibia to the lateral femoral condyle, preventing the tibia from sliding forward on the femur.
- *Posterior cruciate ligament (PCL)* crosses from the *posterior* tibia and lateral meniscus to the medial femoral condyle, preventing the tibia from slipping backward on the femur.

You will not be able to palpate the ACL and PCL since they lie transversely within the knee joint. They are crucial to the anteroposterior stability of the knee.

Inspect the concavities that are usually evident adjacent and superior to each side of the patella, known as the *infrapatellar space* (Fig. 23-76). Occupying these areas is the synovial cavity of the knee, one of the largest joint cavities in the body. It additionally contains the *infrapatellar fat pad* (also known as *Hoffa's fat pad*) and the *infrapatellar bursa*.



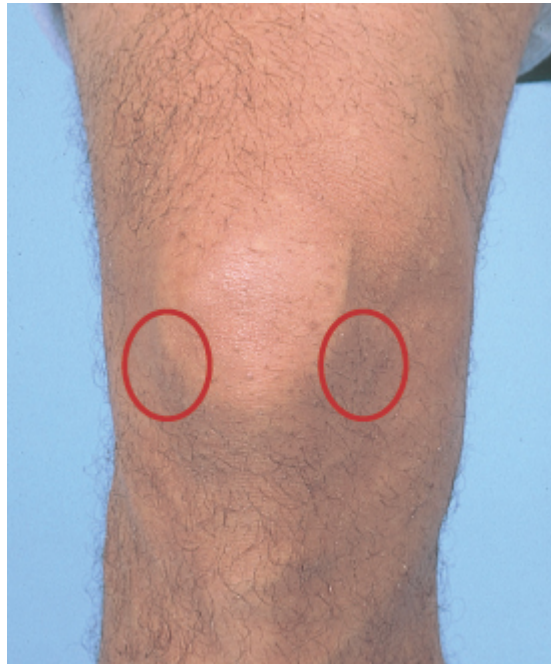

FIGURE 23-76. Infrapatellar spaces of the right knee occupied by the synovial cavity.

Although the synovium is not normally palpable, these areas may become swollen and tender when the joint is inflamed or injured.

This cavity includes an extension 6 cm above the upper border of the patella, lying upward and deep to the quadriceps muscle, called the *suprapatellar recess*. This recess also lies adjacent to the *suprapatellar fat pad* and *suprapatellar bursa*. The joint cavity covers the anterior, medial, and lateral surfaces of the knee as well as the condyles of the femur and tibia posteriorly.

Several *bursae* lie near the knee. The *prepatellar bursa* lies between the patella and the overlying skin. The *anserine bursa* lies 1 to 2 cm below the knee joint on the medial surface, proximal and medial to the attachments of the medial hamstring muscles on the proximal tibia. It cannot be palpated due

to these overlying tendons. Now identify the large *semimembranosus bursa* that communicates with the joint cavity, also on the posterior and medial surfaces of the knee.

Techniques of Examination

Key Components of the Knee Joint Examination

- Inspect gait (knee flexion) and inspect the knee including hollows around the patella (alignment, contour, swelling) and the quadriceps muscles (atrophy, bruising).
- Palpate the tibiofemoral joint (tenderness, ridges). *Medial compartment*: medial femoral condyle, adductor tubercle, medial tibial plateau, and MCL. *Lateral compartment*: lateral femoral condyle, lateral tibial plateau, and LCL. *Patellofemoral compartment*: patella, patellar tendon, tibial tuberosity, prepatellar bursa, anserine bursa, and popliteal fossa.
- Assess range of motion: flexion and extension.
- Perform special maneuvers (if indicated): McMurray test (meniscus), abduction or valgus test (MCL), adduction or varus test (LCL), anterior drawer sign or Lachman test (ACL), and posterior drawer sign (PCL). Effusions: bulge sign, balloon sign, and balloting the patella.

Learn to examine the following structures: the medial and lateral menisci, the LCL and MCL, the ACL and PCL, and the patellar tendon. The ACL and PCL are not palpable but are tested by special maneuvers. Palpation and testing of these structures are especially helpful in primary care diagnosis.

Inspection. Inspect the *gait* for a smooth rhythmic flow as the patient enters the room. The knee should be extended at heel strike and mildly flexed at all other phases of swing and stance.

Stumbling or “giving way” of the knee during heel strike suggests quadriceps weakness or abnormal patellar tracking.

Check the alignment and contours of the knees. Observe for any atrophy of the quadriceps muscles.

Bow-legs (*genu varum*) and knock-knees (*genu valgum*) are common. Quadriceps atrophy can signal hip girdle weakness in older adults.

Inspect the normal hollows around the patella; loss of these hollows can be a sign of swelling in the knee joint and suprapatellar recess. Note any other swelling in or around the knee and which structure it may be related to.

Swelling over the patella occurs in prepatellar bursitis (housemaid's knee). Swelling over the tibial tubercle suggests infrapatellar or, if more medial, anserine bursitis.

Palpation. Ask the patient to sit on the edge of the examining table with the knees hanging relaxed in flexion. In this position, bony landmarks are more visible, and the muscles, tendons, and ligaments are more relaxed, making them easier to palpate. Pay special attention to any areas of tenderness. Pain is a common complaint in knee problems, and localizing the structure causing pain as precisely as possible is important for accurate evaluation and narrowing your differential diagnosis.

- Palpate the *tibiofemoral joint*. Facing the knee, place your thumbs in the soft tissue depressions on either side of the *patellar tendon*. Identify the groove of the tibiofemoral joint. Note that the inferior pole of the patella generally lies at the tibiofemoral joint line in this flexed position. As you press your thumbs downward, you can feel the edge of the tibial plateau. Follow it medially and laterally until you are stopped by the converging femur and tibia. By moving your thumbs upward toward the midline to the top of the patella, you can follow the articulating surface of the femur against the tibia and identify the margins of the joint, which should be palpated for pain.

Note any irregular bony ridges along the joint margins.

Bony enlargement at the joint margins, genu varum deformity, and stiffness lasting ≤ 30 minutes are typical findings in OA

(LRs 11.8, 3.4, and 3.0, respectively).⁴⁸ Crepitus is also common but not diagnostic.

- Palpate the *medial meniscus*. Press on the medial soft tissue depression along the upper edge of the tibial plateau with the tibia slightly internally rotated. Place the knee in slight flexion and palpate the *lateral meniscus* along the lateral joint line.

A medial meniscus tear can manifest as joint line point tenderness and is common after trauma and requires prompt further evaluation.⁴⁹ It is important to recognize that individuals with OA may end up with chronic tears of the meniscus related to abnormal biomechanics and loading of the knee.

- Palpate the *medial joint compartment* (Fig. 23-77) of the tibiofemoral joint with the knee flexed on the examining table to approximately 90°. Pay special attention to any areas of pain or tenderness. Medially, move your thumbs upward to palpate the *medial femoral condyle*. The *adductor tubercle* is posterior to the medial femoral condyle. Move your thumbs downward to palpate the *medial tibial plateau*.

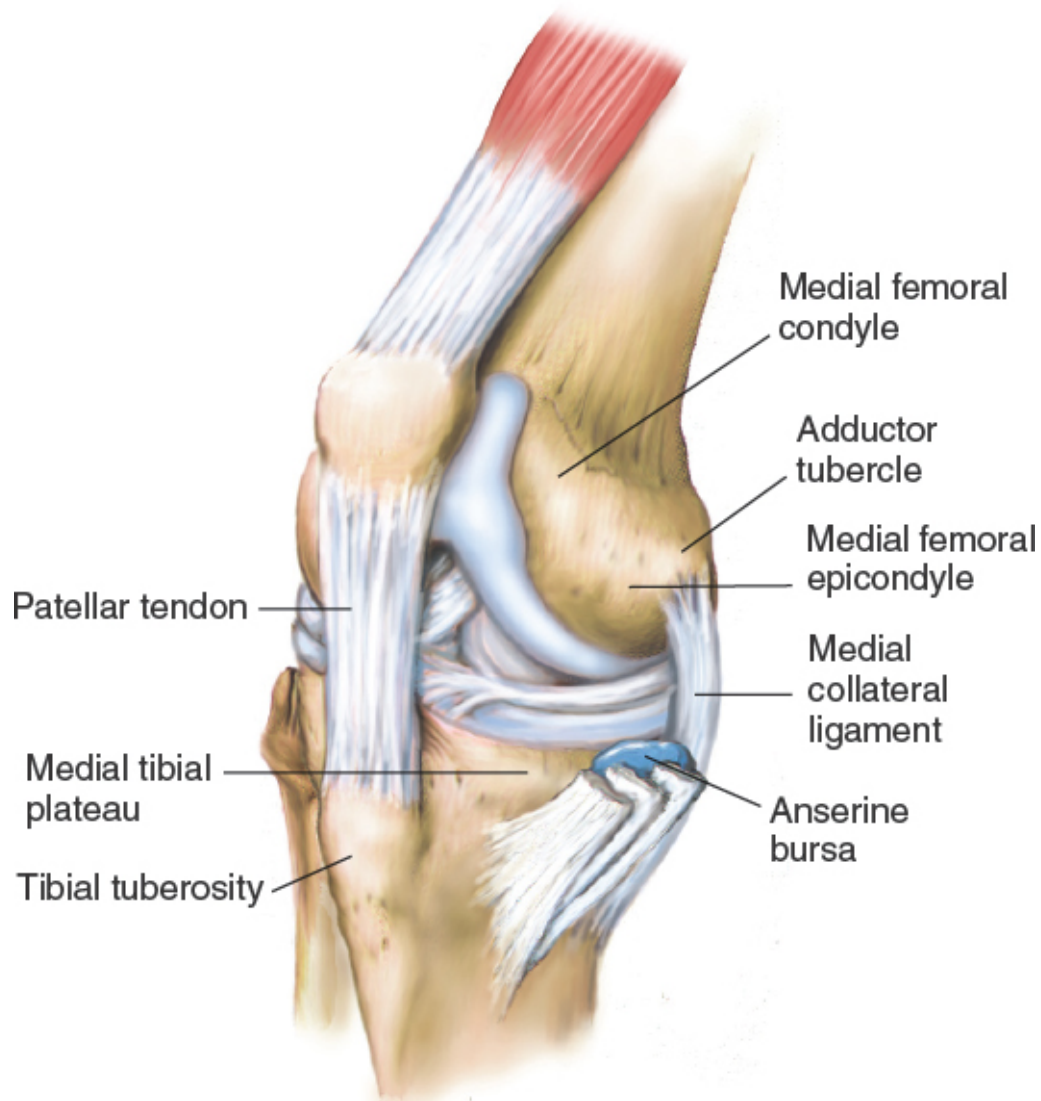

FIGURE 23-77. Structures in the medial compartment of the right knee.

Also medially, palpate along the joint line and identify the *MCL*, which connects the medial epicondyle of the femur to the medial condyle and superior medial surface of the tibia (in flexion, the course may be more posterior than you anticipate). Palpate along this broad, flat ligament from its origin to insertion.

- Now palpate the *lateral joint compartment* of the tibiofemoral joint in the same position, again paying attention to any areas of pain or tenderness. Lateral to the patellar tendon, move your thumbs upward to palpate the *lateral femoral condyle* and downward to palpate the *lateral tibial*

plateau. When the knee is flexed, the femoral epicondyle is lateral to the tibial condyle.

MCL tenderness after injury is suspicious for an MCL tear. LCL injuries are less frequent. When either is injured, search for injury to the other ligaments and soft tissues of the knee that are also often affected.

Also, on the lateral surface, ask the patient to cross one leg so that the ankle rests on the opposite knee and find the *LCL*, a firm cord that runs from the lateral femoral epicondyle to the head of the fibula.

- Then palpate the *patellofemoral joint compartment*. Locate the patella and trace the patellar tendon distally until you palpate the tibial tuberosity. Ask the patient to extend the knee to make sure the patellar tendon is intact.

Tenderness over the tendon or inability to extend the knee suggests a partial or complete tear of the patellar tendon.

With the patient supine and the knee extended, compress the *patella* against the underlying femur, and gently move it medially and laterally, assessing for crepitus and pain. Ask the patient to tighten the quadriceps as the patella moves distally in the trochlear groove. Check for a smooth sliding motion (*patellofemoral grinding test*).

Pain and crepitus arise from the roughened undersurface of the patella as it articulates with the femur. Similar pain may occur when using the stairs or getting up from a chair.

Pain with compression and patellar movement during quadriceps contraction occur in chondromalacia. Two of three findings are most diagnostic of the *patellofemoral pain syndrome*: pain with quadriceps contraction, pain with squatting, and pain with palpation of the posteromedial/or lateral patellar border.^{50,51}

- Palpate for any thickening or swelling in the *suprapatellar recess* and along the margins of the patella (Fig. 23-78). Start 10 cm above the superior border of the patella, well above the recess, and feel the soft tissues between your thumb and fingers. Note any muscular tenderness.

Move your hand distally in progressive steps, trying to identify fluid or swelling in the recess if present. Continue your palpation along the sides of the patella. Note any tenderness or increased warmth.

Swelling around the patella may point to synovial thickening or effusion of the knee joint (Fig. 23-79).



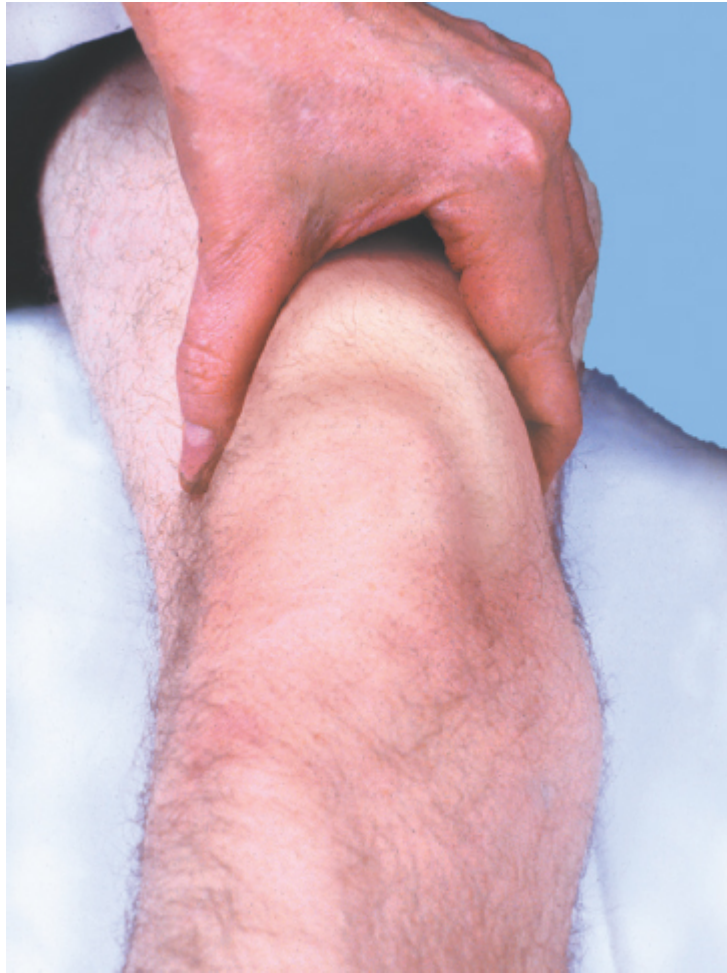

FIGURE 23-78. Palpating the suprapatellar pouch of the left knee.



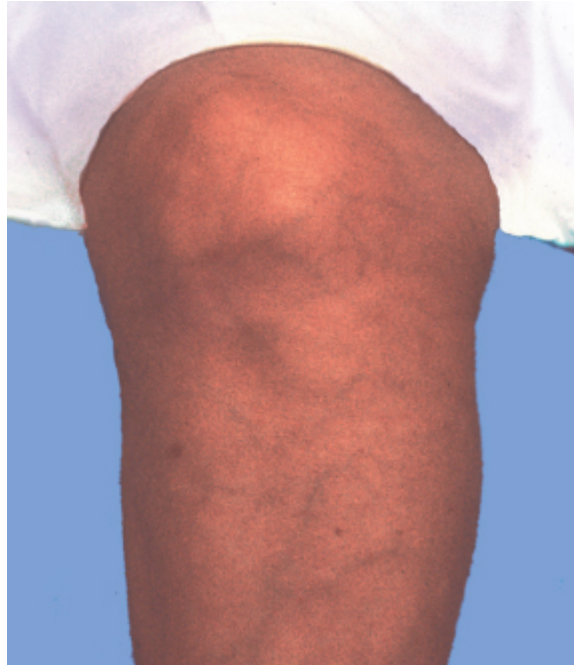

FIGURE 23-79. Effusion of the knee joint.

Thickening, boggiess, or warmth often occurs with synovitis. Nontender effusions are common in OA.

- Check three other bursae for boggiess or swelling. Palpate the *prepatellar bursa*. Palpate over the *anserine bursa* on the posteromedial side of the knee between the MCL and the tendons inserting on the medial tibial plateau. On the posterior surface, with the leg extended, check the medial aspect of the *popliteal fossa*.

Prepatellar bursitis is often triggered by excessive kneeling.

Anserine bursitis can be seen in running, valgus knee deformity, or OA.

A popliteal or “Baker” cyst can result from distention of the gastrocnemius semimembranosus bursa from underlying arthritis or trauma.

See examination techniques for gross assessment of knee joint effusions, p. 809.

Range of Motion. Now assess knee ROM; refer to [Box 23-17](#) for specific muscles responsible for each movement and for instructions to the patient.

Box 23-17. Range of Motion of the Knee Joint

Knee Movement	Primary Muscles Affecting Movement	Patient Instructions
Flexion	Hamstring group: biceps femoris, semitendinosus, and semimembranosus	“Bend your knee.”
Extension	Quadriceps: rectus femoris, vastus medialis, lateralis, and intermedius	“Straighten your leg.” Crepitus with flexion and extension can signal patellofemoral OA, a probable precursor of knee OA. ⁵⁰

Special Maneuvers. You will often need to test ligamentous stability and integrity of the medial and lateral menisci, the MCL and LCL, the patellar tendon, and the ACL and PCL, particularly when there is a history of trauma or knee pain ([Box 23-18](#)).^{48,52–55} Always examine both knees and compare findings.

ACL tears are notably more frequent in women, attributed to ligamentous laxity related to estrogen cycling and to differences in anatomy and neuromuscular control. ACL injury prevention programs are now common, especially for young women playing high school or college sports who are especially vulnerable to these sorts of injuries.

Box 23-18. Special Maneuvers for Examining the Knee

Structure	Maneuver
	McMurray Test. With the patient supine, grasp the heel and flex the knee. Cup your other hand over the knee joint with fingers and thumb along the medial joint line. From the heel, externally rotate the lower leg, then push on the lateral side to apply a valgus stress on the medial side of the joint. At the same time, slowly extend the lower leg in external rotation.

Medial Meniscus and Lateral Meniscus



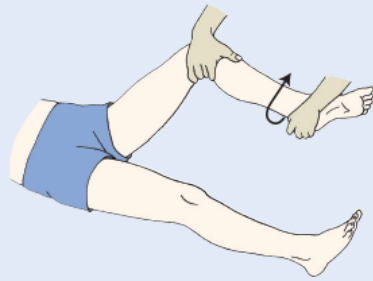

The same maneuver with internal rotation of the foot stresses the lateral meniscus.

If a click is felt or heard at the joint line during flexion and extension of the knee, or if tenderness is noted along the joint line, further assess the meniscus for a tear.

Medial Collateral Ligament (MCL)



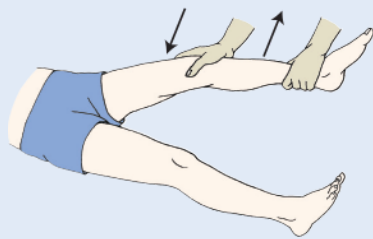

Abduction (or Valgus) Stress Test. With the patient supine and the knee slightly flexed, move the thigh about 30° laterally to the side of the table. Place one hand against the lateral knee to stabilize the femur and the other hand around the medial ankle. Push medially against the knee and pull laterally at the ankle to open the knee joint on the medial side (*valgus stress*). Feel for excessive widening of the joint and lack of endpoint that may signal the ligament is no longer intact.

Lateral Collateral Ligament (LCL)

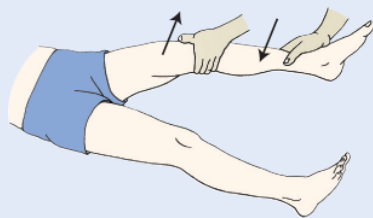

Adduction (or Varus) Stress Test. With the thigh and knee in the same position, change your position so that you can place one hand against the medial surface of the knee and the other around the lateral ankle. Push laterally against the knee and pull medially at the ankle to open the knee joint on the lateral side (*varus stress*). Feel for excessive widening of the joint and lack of endpoint that may signal the ligament is no longer intact.

Anterior Cruciate Ligament (ACL)

Note: With all ACL testing, PCL testing should also be done. This is because a torn PCL will allow the tibia to sag backward relative to the femur. As a result, an anterior drawer or Lachman test may feel positive, but actually reflect drawing the tibia forward into normal position in the setting of a torn PCL.

Anterior Drawer Sign. With the patient supine, hips flexed, and knees flexed to 90° and feet flat on the table, cup your hands around the knee with the thumbs on the medial and lateral joint line and the fingers on the medial and lateral insertions of the hamstrings. Sit on the patient's foot to ensure it does not move during the maneuver. Draw the tibia forward and observe if it slides forward (like a drawer) from under the femur. Compare the degree of forward movement with that of the opposite knee. The knee should have a firm endpoint with minimal movement. Lack of a firm endpoint with excessive movement may indicate the ACL is no longer intact.



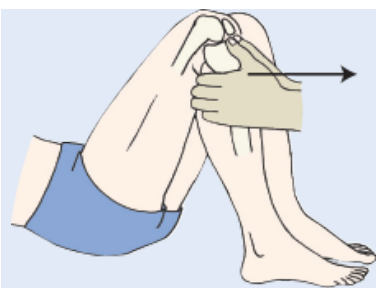

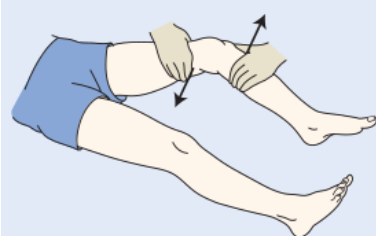

Lachman Test. Place the knee in 15° of flexion and mild external rotation. Grasp the distal femur on the lateral side with one hand and the proximal tibia on the medial side with the other. With the thumb of the tibial hand on the joint line, forcefully and simultaneously pull the tibia forward and the femur back. Estimate the degree of forward excursion. There should be a firm endpoint to any forward movement. Lack of a firm endpoint with excessive movement may indicate the ACL is no longer intact.

Posterior Cruciate Ligament (PCL)



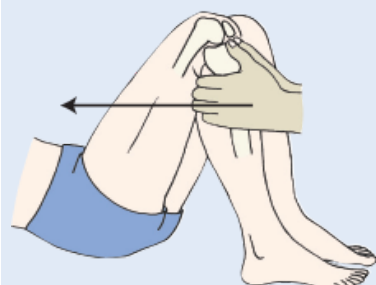

Posterior Drawer Sign. Position the patient and place your hands in the positions described for the anterior drawer test. Sit on the patient's foot to minimize foot movement. Push the tibia posteriorly and observe the degree of backward movement in the femur. There should be minimal posterior movement and excursion of the tibia relative to the femur. Excessive movement suggests an insufficient or torn PCL.

A palpable click or pop along the medial or lateral joint line is a positive test for a tear of the posterior portion of the medial meniscus (positive LR of 4.5).⁴⁸ The tear may displace meniscal tissue causing “locking” on full knee extension or movement of the loose tissue causing clicking.

Pain or a gap in the medial joint line is a positive test for an MCL injury (sensitivity 79% to 89%; specificity 49% to 99%).⁴⁸

Pain or a gap in the lateral joint line points is a positive test for LCL injury (less common than MCL injuries).

A few degrees of forward movement are normal if equally present on the opposite side.

A forward jerk showing the contours of the upper tibia is a positive test, or anterior drawer sign, with a positive LR of 11.5 for an ACL tear.⁴⁸

ACL injuries result from knee hyperextension, direct blows to the knee, and twisting or landing on an extended hip or knee.

The Lachman test is more sensitive for an ACL tear than the anterior drawer sign. Significant forward excursion is a positive test for an ACL tear (positive LR of 17.0).⁴⁸

If the proximal tibia falls back, this is a positive test for PCL injury (positive LR of 97.8).⁴⁸

Isolated PCL tears are less common, usually resulting from a direct blow to the proximal tibia.

Special Techniques: Tests for Knee Joint Effusions

Learn to apply three tests for approximating the amount of fluid in the knee joint: the bulge sign, the balloon sign, and balloting the patella.

Bulge Sign (for Minor Effusions). With the knee extended, place the left hand above the knee and apply pressure on the suprapatellar recess to displace or “milk” fluid downward (Fig. 23-80). Stroke downward on the medial aspect of the knee and apply pressure to force fluid into the lateral area (Fig. 23-81). Tap the knee just behind the lateral margin of the patella with the right hand (Fig. 23-82).



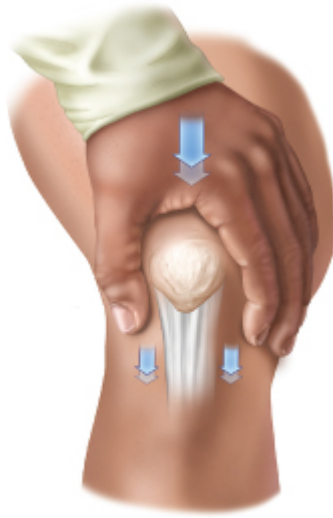

Milk downward

FIGURE 23-80. Bulge sign—Step 1: Displace (“milk”) fluid downward from suprapatellar recess.

A bulge on the medial side between the patella and the femur is a *positive test* for effusion.



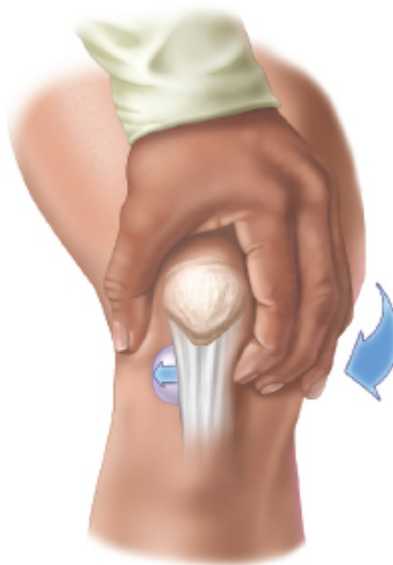

Apply medial
pressure

FIGURE 23-81. Bulge sign—Step 2: Then force fluid to lateral area by applying pressure on medial aspect of knee.



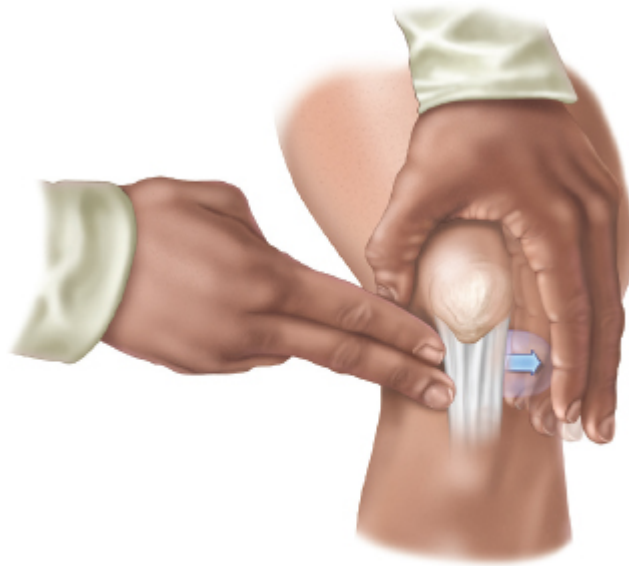

Tap and watch
for fluid wave

FIGURE 23-82. Bulge sign—Step 3: Tap the bulge formed by accumulated fluid on the lateral margin of the patella.

Balloon Sign (for Major Effusions). Place the thumb and index finger of your right hand on each side of the patella; with the left hand, compress the suprapatellar recess against the femur ([Fig. 23-83](#)). Palpate for fluid ejected or “ballooning” into the spaces next to the patella under your right thumb and index finger.



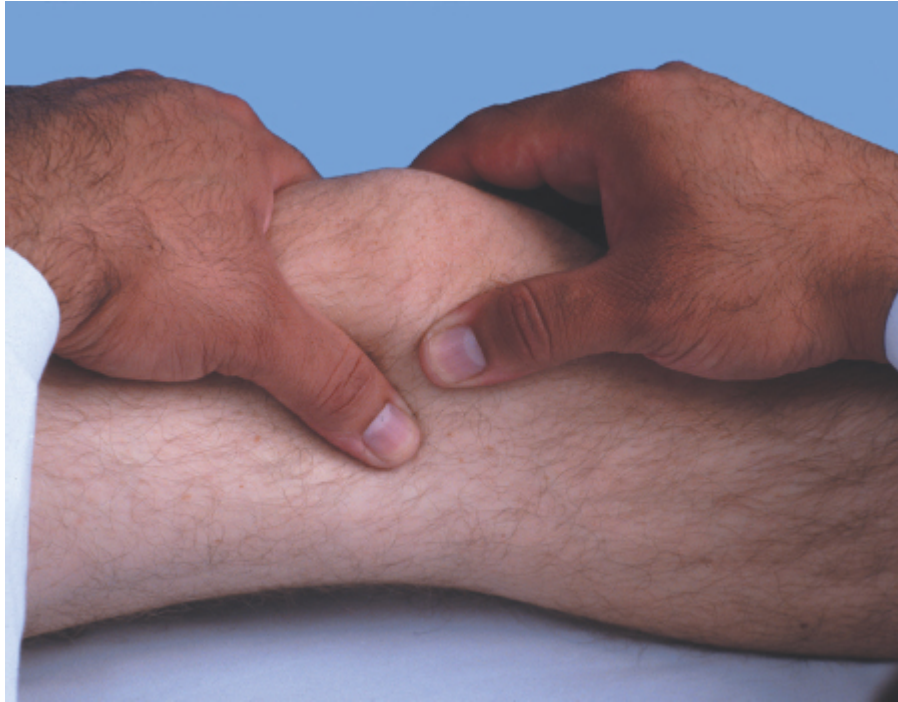

FIGURE 23-83. Displacing fluid from suprapatellar recess downward while compressing both sides of the knee to observe patella “balloon up” (balloon sign).

A palpable fluid wave is a *positive test* or “balloon sign.” A palpable returning fluid wave into the suprapatellar recess further confirms a major effusion, present in knee fractures (LR 2.5).⁴⁸

Balloting of the Patella (for Major Effusions). To assess large effusions, you can also compress the suprapatellar pouch and “ballotte” or push the patella sharply against the femur (Fig. 23-84). Watch for fluid returning to the suprapatellar pouch and feel for movement of the patella within the underlying effusion.



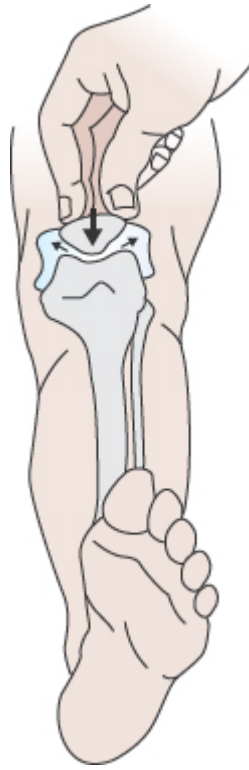

FIGURE 23-84. Pushing sharply (balloting) the patella against femur in fluid-filled knee.

A palpable patellar click with compression may also occur but yields more false positives.

A palpable fluid wave returning into the recess is also a *positive test* for a major effusion.

Ankle Joint and Foot

The total weight of the body is transmitted through the ankle to the foot. The ankle and foot must balance the body and absorb the impact of the heel strike and gait. Despite thick padding along the toes, sole, and heel and stabilizing ligaments at the ankles, the ankle and foot are frequent sites of sprain and bony injury.

The ankle is a hinge joint formed by the *tibia*, the *fibula*, and the *talus*. The tibia and fibula act as a mortise, with the tibia and fibula cradling the talus and stabilizing side-to-side movement.

The principal joints of the ankle are the *tibiotalar joint*, between the tibia and the talus, and the *subtalar (talocalcaneal) joint* (Fig. 23-85).

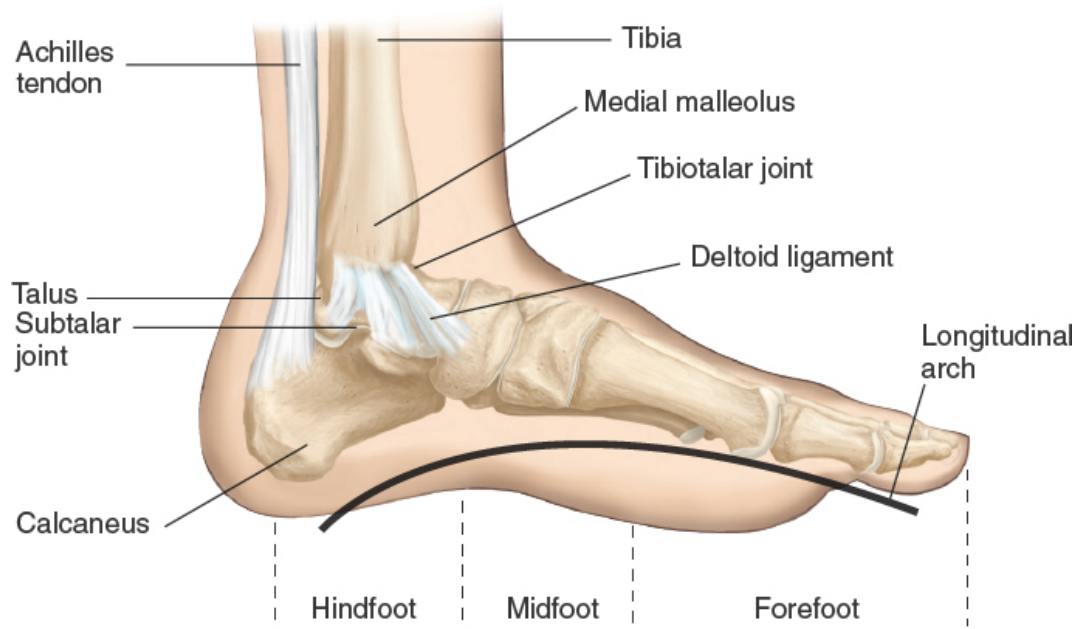

FIGURE 23-85. Anatomy of left ankle, medial view.

Note the principal landmarks of the ankle: the *medial malleolus*, the bony prominence at the distal end of the tibia, and the *lateral malleolus*, at the distal end of the fibula. Lodged under the talus and jutting posteriorly is the *calcaneus*, or heel bone.

An imaginary line, the *longitudinal arch*, spans the foot, extending from the calcaneus of the hind foot along the tarsal bones of the midfoot (see cuneiform, navicular, and cuboid bones in Fig. 23-86) to the forefoot metatarsals and toes. The *heads of the metatarsals* are palpable in the ball of the foot. In the forefoot, identify the *metatarsophalangeal joints*, proximal to the webs of the toes, and the *PIP and DIP joints* of the toes.

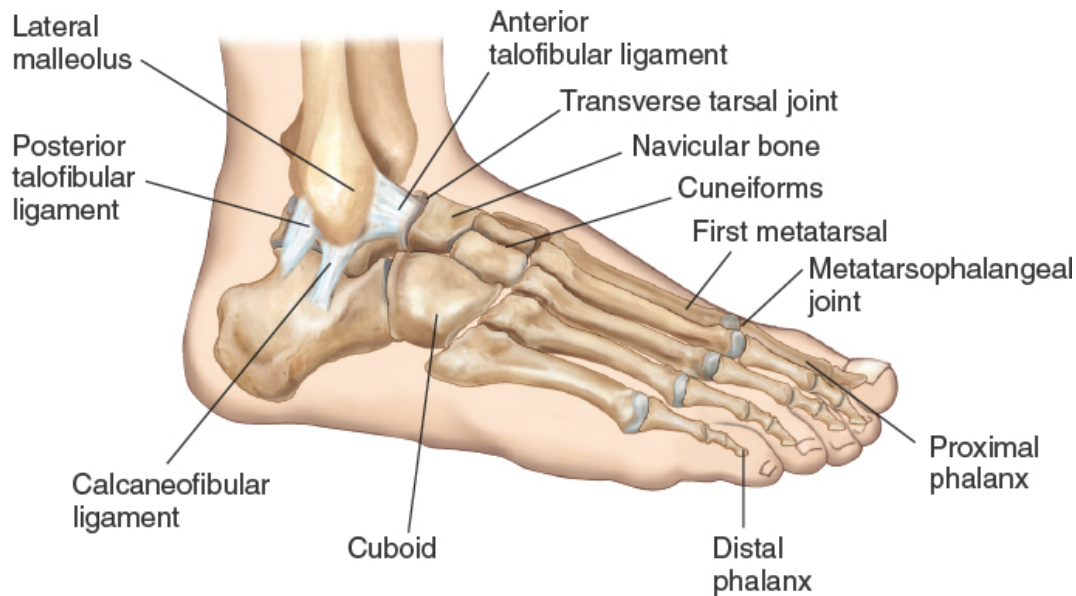

FIGURE 23-86. Anatomy of right ankle, lateral view.

Movement at the ankle joint is limited to dorsiflexion and plantar flexion. *Plantar flexion* is powered by the gastrocnemius, the soleus, and plantaris, with the tibialis posterior and toe flexors playing supporting roles. The strong *Achilles tendon* attaches the gastrocnemius and soleus muscles to the posterior calcaneus. The *dorsiflexors* include the tibialis anterior and the toe extensors. They lie prominently on the anterior surface, or *dorsum*, of the ankle, anterior to the malleoli.

Muscles in the *lateral compartment* are responsible for *eversion* of the foot and include the fibularis longus and fibularis brevis, which run under the lateral malleolus and move the foot outward.

Muscles in the *medial compartment* of the foot are responsible for *inversion* of the foot (heel bows inward) and include the tibialis posterior and anterior muscles. The tibialis posterior runs just behind the medial malleolus with the toe extensors.

Ligaments extend from each malleolus onto the foot.

- Medially, the triangle-shaped *deltoid ligament* fans out from the inferior surface of the medial malleolus to the talus and proximal tarsal bones, protecting against stress from eversion (heel bows outward).

- Laterally, the three ligaments are less substantial with higher risk for injury from inversion injuries. They include the *anterior talofibular ligament* (often most at risk), the *calcaneofibular ligament*, and the *posterior talofibular ligament* (see [Fig. 23-85](#)).

The plantar fascia inserts on the medial tubercle of the calcaneus.

Techniques of Examination

Key Components of the Ankle Joint and Foot Examination

- Inspect the ankle and foot (deformities, nodules, swelling, calluses, corns).
- Palpate the ankle joint (bogginess, swelling, tenderness), Achilles tendon (nodules, tenderness), calcaneus, plantar fascia (spurs, tenderness), medial and lateral ankle ligaments, medial and lateral malleolus (tenderness, swelling, ecchymoses), metatarsophalangeal (MTP) joints (tenderness), metatarsals (tenderness, abnormalities), gastrocnemius, and soleus (defect, tenderness, swelling).
- Assess range of motion: flexion (plantar flexion) and extension (dorsiflexion), and inversion and eversion.
- Perform special maneuvers (if indicated). *Tests for joint integrity:* tibiotalar, subtalar or talocalcaneal, talocrural, transverse tarsal, and metatarsophalangeal. Test for Achilles tendon integrity.

Inspection. Observe all surfaces of the ankles and feet, noting any deformities, nodules, swelling, calluses, or corns.

See [Table 23-10, Abnormalities of the Feet, p. 836](#), and [Table 23-11, Abnormalities of the Toes and Soles, p. 837](#).

Palpation. With your thumbs, palpate the anterior aspect of each *ankle joint*, noting any bogginess, swelling, or tenderness ([Fig. 23-87](#)).



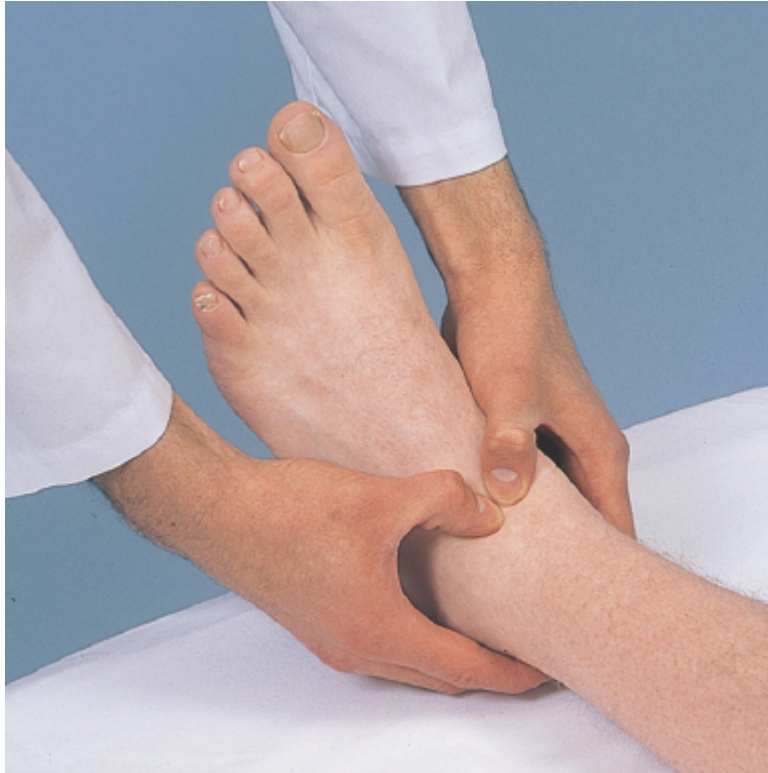

FIGURE 23-87. Palpating the left anterior ankle joint.

Localized tenderness is often present in arthritis, ligamentous injury, bony injury or infection.

Feel along the *Achilles tendon* for nodules and tenderness.

Check for rheumatoid nodules, which can be seen along the Achilles. Focal thickening and tenderness in the Achilles tendon are commonly found in Achilles tendinitis, bursitis, or partial tear from trauma.

Palpate the *heel*, especially the posterior and inferior calcaneus, and the plantar fascia for tenderness.

Bone spurs are common on the calcaneus and may not be pathologic.

Focal heel tenderness at the attachment site of the plantar fascia is typical of plantar fasciitis. Risk factors are anatomic (overpronation, flat feet), improper footwear, excessive use, and

overtraining with overstriding in prolonged heel-strike exercise. Presence or absence of a heel spur does not change the diagnosis.⁵⁶

Palpate for tenderness over the *medial* and *lateral ankle ligaments* and the *medial* and *lateral malleolus*, especially in cases of trauma. In trauma, the distal tips of the tibia and fibula should also be palpated.

Most ankle sprains involve foot inversion and injury to the weaker lateral ligaments (anterior talofibular and calcaneofibular), with overlying tenderness, swelling, and ecchymosis.

After trauma, pain in the malleolar zone plus either bone tenderness over the posterior aspects of either malleolus (or over the navicular or base of the fifth metatarsal) or an inability to bear weight for four steps is suspicious for ankle fracture and warrants radiography (known as the *Ottawa ankle and foot rules*).^{56–58}

Watch also for tenderness and excessive movement with compression of the tibia and fibula toward each other, which may signal damage to the anterior-inferior tibiofibular ligament and a high ankle sprain.

Palpate the *metatarsophalangeal (MTP) joints* for tenderness (Fig. 23-88). Compress the forefoot between the thumb and fingers. Exert pressure just proximal to the heads of the first and fifth metatarsals.



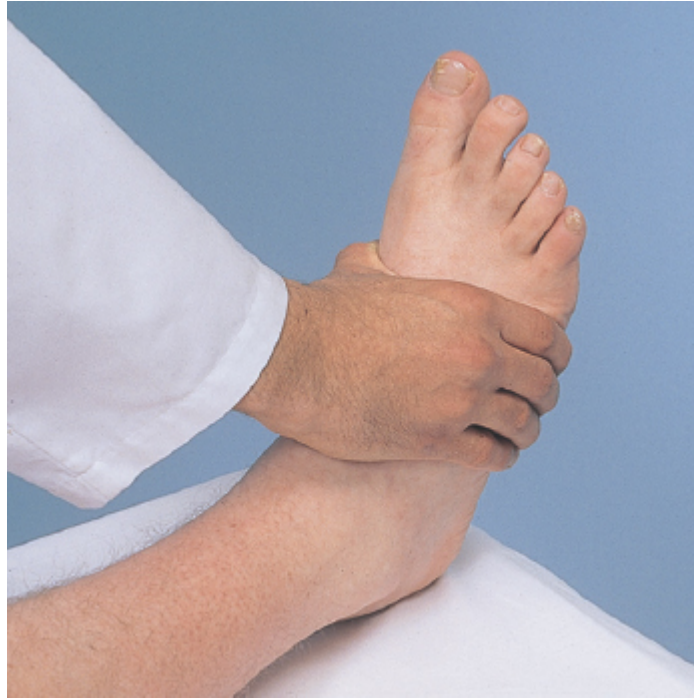

FIGURE 23-88. Palpating metatarsophalangeal joints.

Tenderness along the posterior medial malleolus is seen in posterior tibial tendinitis. This can also be seen along the lateral malleolus with fibularis longus or brevis tendinitis.

Acute inflammation with tenderness and erythema of the first MTP joint is common in gout.

Palpate the heads of the five metatarsals and the grooves between them with your thumb and index finger ([Fig. 23-89](#)). Place your thumb on the dorsum of the foot and your index finger on the plantar surface. Move the metatarsal heads relative to each other, evaluating both for increased laxity and pain with motion.



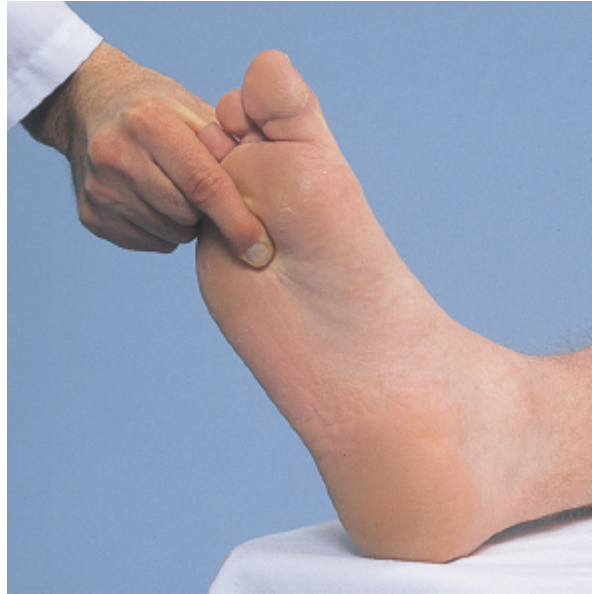

FIGURE 23-89. Palpating the metatarsal heads and grooves.

Pain and tenderness, called *metatarsalgia*, occurs in trauma, arthritis, and vascular compromise.

Tenderness over the third and fourth metatarsal heads on the plantar surface is suspicious for Morton neuroma (see p. 836).

Forefoot abnormalities like hallux valgus, metatarsalgia, and Morton neuroma are more common in those who wear high-heeled shoes and shoes with narrow or pointed toe boxes.

Palpate the *gastrocnemius* and *soleus* muscles on the posterior lower leg. Their common tendon, the *Achilles*, is palpable from about the lower third of the calf to its insertion on the calcaneus.

A defect in the muscles, tenderness, and swelling may signal a ruptured Achilles tendon.

Tenderness and thickening of the tendon, at times with a protuberant posterolateral bony process of the calcaneus, suggests Achilles tendinitis.

Range of Motion. Assess *flexion* and *extension* at the tibiotalar (ankle) joint. In the foot, assess *inversion* and *eversion* at the subtalar and transverse tarsal joints. The ankle should normally have about 20° of dorsiflexion and

about 50° of plantar flexion from neutral. The foot has about 35° of inversion and about 25° of eversion from neutral ([Box 23-19](#)).

Box 23-19. Range of Motion of the Ankle Joint and Foot

Ankle and Foot Movement	Primary Movement	Muscles	Affecting Patient Instructions
Ankle Flexion (Plantar Flexion)		Gastrocnemius, soleus, plantaris, and tibialis posterior	"Point your foot toward the floor."
Ankle Extension (Dorsiflexion)		Tibialis anterior, extensor digitorum longus, and extensor hallucis longus	"Point your foot toward the ceiling."
Inversion		Tibialis posterior and anterior	"Turn the sole of your foot inward or toward your midline."
Eversion		Fibularis longus and brevis	"Turn the sole of your foot outward or away from your midline."

Special Maneuvers. Perform the following maneuvers to determine joint integrity.

Testing Integrity of the Ankle (tibiotalar) Joint. Dorsiflex and plantar flex the foot at the ankle.

Pain during movements of the ankle and the foot helps to localize possible arthritis.

Excessive movement suggests laxity from ligamentous injury.

Testing Integrity of the Subtalar (Talocalcaneal) Joint. Stabilize the ankle with one hand, grasp the heel with the other, and invert and evert the foot by turning the heel inward then outward in a maneuver called the *talar tilt test* ([Figs. 23-90 and 23-91](#)).



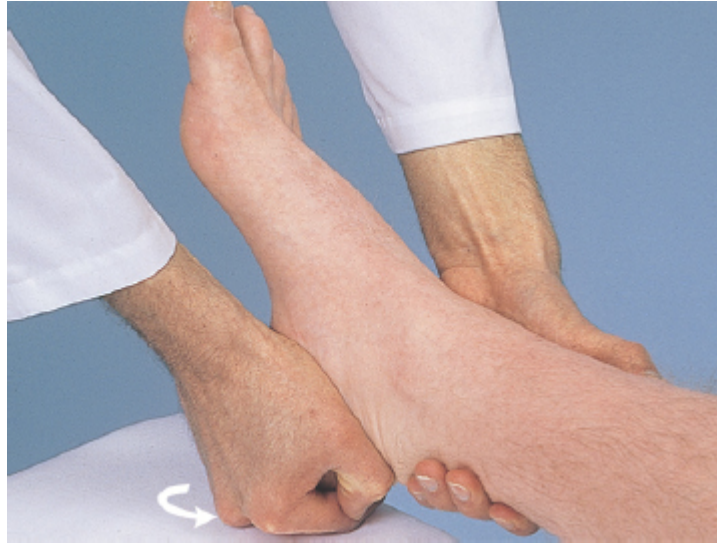

FIGURE 23-90. Testing integrity of subtalar (talocalcaneal) joint by inverting the heel.



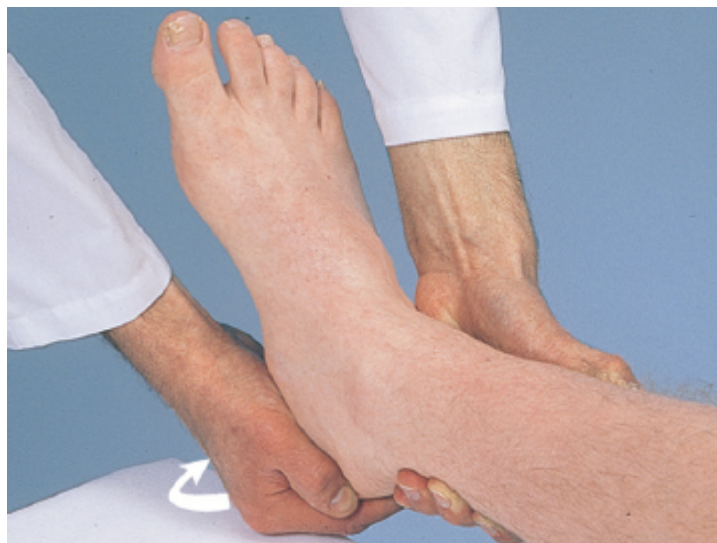

FIGURE 23-91. Testing integrity of subtalar (talocalcaneal) joint by everting the heel.

Testing Integrity of the Talocrural Joint. Grasp the anterior part of the lower leg with one hand and the posterior portion of the heel with the other. From this position, attempt to draw the heel forward under the tibia. You should feel a hard end point.

Excessive movement or lack of a hard end point suggests injury to the anterior talofibular ligament.

Testing Integrity of the Transverse Tarsal Joint. Stabilize the heel and invert and evert the forefoot (Figs. 23-92 and 23-93).



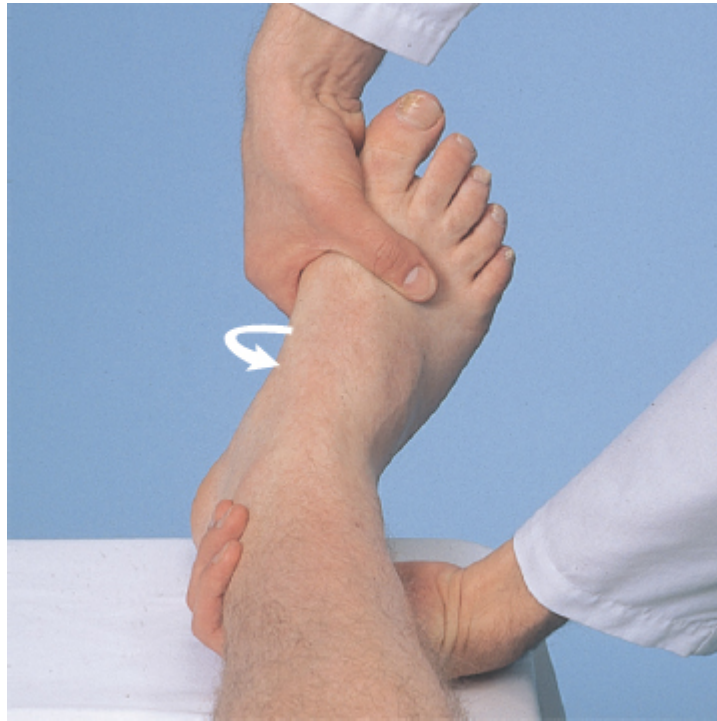

FIGURE 23-92. Testing integrity of transverse tarsal joint by inverting the forefoot.



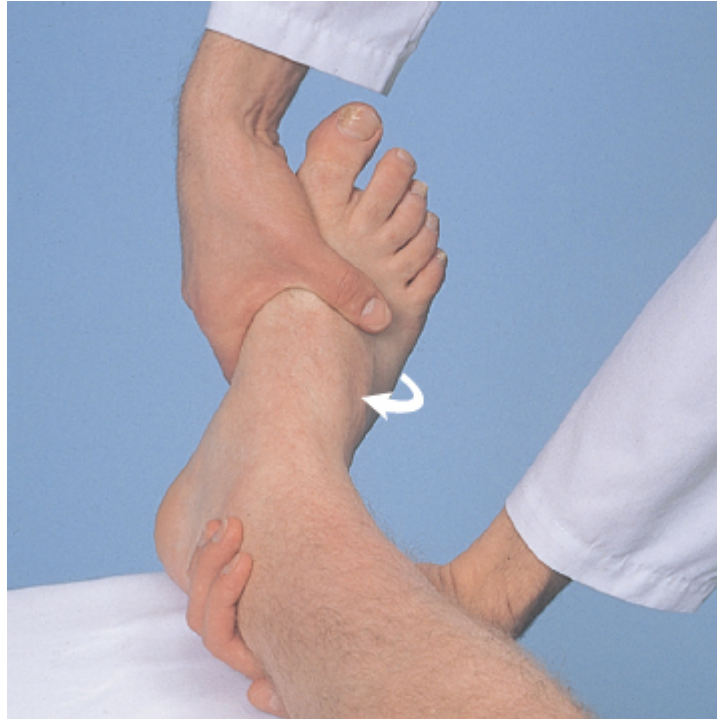

FIGURE 23-93. Testing integrity of transverse tarsal joint by everting the forefoot.

Closely observe which movements are most uncomfortable for your patient. An arthritic joint frequently causes pain when moved in any direction, whereas a ligamentous sprain produces pain when the ligament is stretched. For example, often, ankle sprain inversion with plantar flexion of the foot causes pain, whereas eversion with plantar flexion is relatively pain free.

Testing Integrity of Metatarsophalangeal Joints. Move the proximal phalanx of each toe up and down.

Pain may suggest acute synovitis. Instability occurs in chronic synovitis and claw-toe deformity.

Testing Integrity of the Achilles Tendon. To test its integrity, place the patient prone with the knee and ankle flexed at 90°, or, alternatively, ask the patient to kneel on a chair. Squeeze the calf and watch for plantar flexion at the ankle.

Absent plantar flexion is a *positive test* for Achilles tendon rupture. Sudden severe pain “like a gunshot” with ecchymosis

from the calf into the heel and a flat-footed gait with absent “toe-off” may all be present.

SPECIAL TECHNIQUES

Measuring Leg Length

To measure leg length, the patient should be relaxed in the supine position and symmetrically aligned with legs extended. With a tape, measure the distance between the anterior superior iliac spine and the medial malleolus (Fig. 23-94). The tape should cross the knee on its medial side.

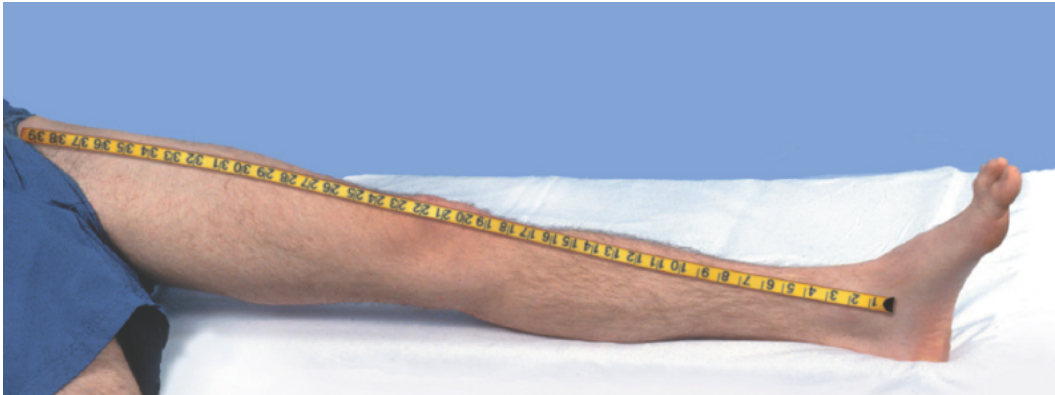

FIGURE 23-94. Measuring leg length from anterior superior iliac spine to medial malleolus.

Measured leg length is the same in scoliosis in spite of the appearance of a leg-length discrepancy.

Describing Limited Joint Motion

Use a *goniometer* to measure ROM in degrees. In Figures 23-95 and 23-96, the red lines show the range of the patient’s ROM, and the black lines show the normal range.

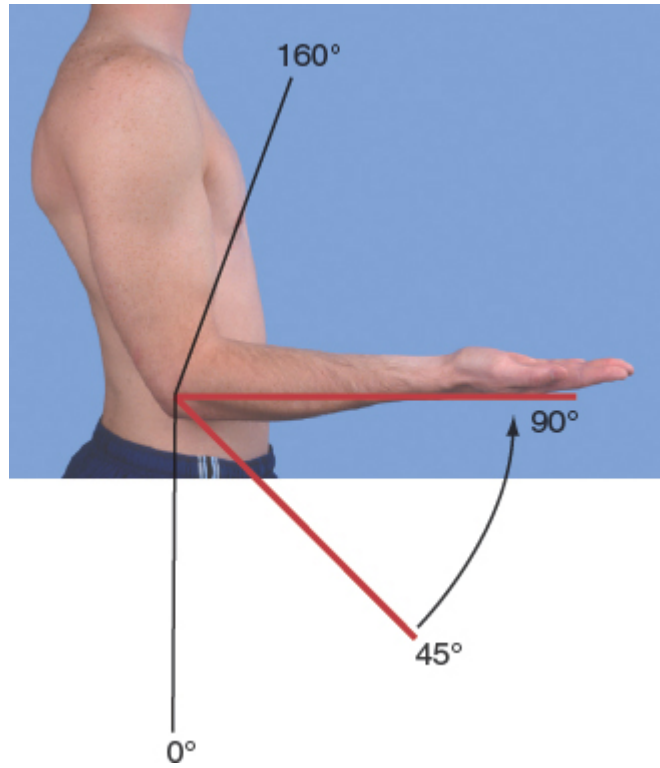

FIGURE 23-95. Normal (*black*) and patient's measured (*red*) range of motion of elbow flexion.

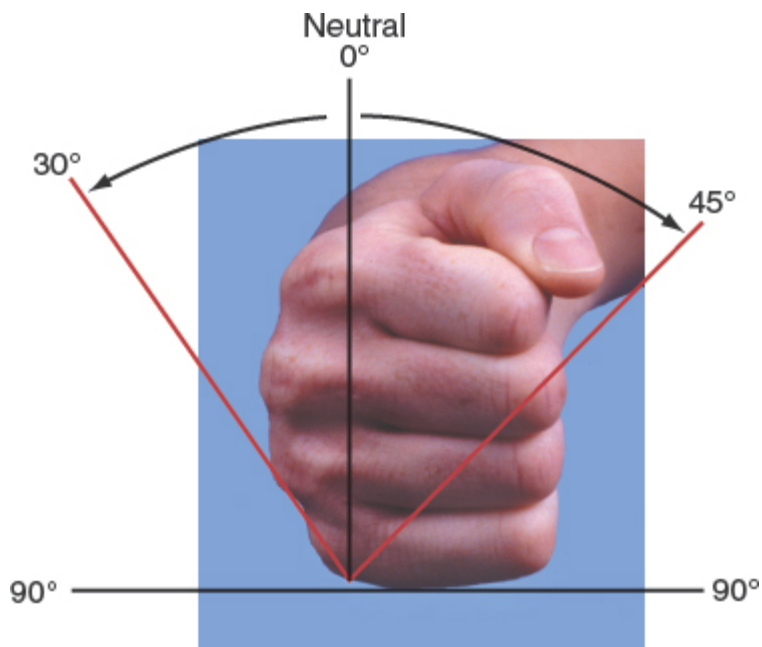

FIGURE 23-96. Normal (*black*) and patient's measured (*red*) range of motion of elbow pronation and supination.

Observations may be described in several ways. The numbers in parentheses show abbreviated descriptions.

A. The elbow flexes from 45° to 90° ($45^\circ \rightarrow 90^\circ$),

-or-

The elbow has a flexion deformity of 45° and can be flexed farther to 90° ($45^\circ \rightarrow 90^\circ$).

B. Supination at elbow = 30° ($0^\circ \rightarrow 30^\circ$)

Pronation at elbow = 45° ($0^\circ \rightarrow 45^\circ$)

RECORDING YOUR FINDINGS

Use anatomical terms specific to the structure and function of individual joint problems to make your write-up of musculoskeletal findings more meaningful and informative. Describe the precise location of pathology or pain and which specific movements replicate the patient's pathology.

Recording the Musculoskeletal System Examination

"Full range of motion in all joints of the upper and lower extremities. No evidence of swelling or deformity."

OR

"Full range of motion in all joints. Hand with Heberden nodes at the DIP joints, Bouchard nodes at PIP joints. Mild pain with flexion, extension, and rotation of both hips. Full range of motion in the knees, with moderate crepitus. No effusion but bony enlargement along the tibiofemoral joint line bilaterally. Both feet with hallux valgus at the first MTP joints."

OR

“Right knee with moderate effusion and tenderness over medial meniscus along the joint line. Moderate laxity of ACL on Lachman test. Moderate laxity with joint gapping noted on MCL stress testing. PCL and LCL intact with stress testing—no posterior drawer sign or tenderness with varus stress. Patellar tendon intact without tenderness with patient able to extend lower extremity without difficulty. Hamstring tendons with no tenderness to palpation. Good range of motion without significant pain in the hip and ankle. No other deformity or swelling.”

These findings suggest OA.

These findings suggest injury tear of the medial meniscus, MCL and ACL, possibly from sports injury or trauma and require prompt evaluation.

Keep in mind that strength should be evaluated across all joints of concern and documented as part of your examination. Strength testing is addressed separately (for these techniques, see [Chapter 24](#), Nervous System, pp. 871–879).

HEALTH PROMOTION AND COUNSELING: EVIDENCE AND RECOMMENDATIONS

Important Topics for Health Promotion and Counseling

- Low back pain
- Osteoporosis
- Preventing falls

The integrity of the musculoskeletal system brings many features of a healthy lifestyle into play—nutrition, fitness, optimal weight, and prevention of injury. Each joint has specific vulnerabilities to trauma and wear. Staying active, eating well, avoiding obesity, and learning to independently manage

disease when it arises all help protect and preserve well-functioning joints and muscles and prevent or delay the onset of arthritis, chronic back pain, and osteoporosis, all important targets for Healthy People 2020.⁵⁹

Low Back Pain

The estimated lifetime prevalence of low back pain in the U.S. population is more than 80%.¹³ Spinal disorders are among the most frequent reasons for adult outpatient visits, and the annual U.S. economic costs attributed to diagnosing and managing low back pain and lost productivity has been estimated to exceed \$100 billion.^{60,61}

Most patients with acute low back pain get better within 6 weeks; however, about one-third of patients may have persistent moderate intensity pain 1 year later, some with substantial disability.⁶² Clinical guidelines emphasize nonpharmacologic approaches for patients with nonspecific acute low back pain symptoms, including reassurance, staying active, heat, massage, acupuncture, and spinal manipulation therapy.⁶² Recommended pharmacologic treatments include nonsteroidal anti-inflammatory drugs and smooth muscle relaxants. Factors associated with poor outcomes include inappropriate beliefs that low back pain is a serious clinical condition, maladaptive pain-coping behaviors (avoiding work, movement, or other activities for fear of causing back damage), multiple nonorganic physical examination findings, psychiatric disorders, poor general health, high levels of baseline functional impairment, and low work satisfaction.^{13,63}

See Table 23-4, Low Back Pain, p. 828, for serious causes of low back pain, including back pain with sciatica or neurogenic claudication, compression fracture, malignancy, ankylosing spondylitis, and infection including osteomyelitis.

Appropriate treatments for chronic low back pain include those for acute low back pain as well as back exercises, multidisciplinary rehabilitation programs, mindfulness-based stress reduction, and behavioral therapy.⁶² The American College of Physicians cites evidence supporting duloxetine and tramadol as second-line pharmacologic therapies, though noting that opioids should be used cautiously, given their adverse effects and risks for abuse.⁶⁴

Treatment for acute lumbosacral radicular pain will depend upon the underlying cause and extent of neurologic deficits.

Studies show that psychosocial factors, now called “yellow flags,” strongly affect the course of low back pain.⁵⁹ Ask about anxiety, depression, and work stress. Assess any maladaptive coping, inappropriate fears or beliefs, or tendency to somatization.

Osteoporosis

Osteoporosis, characterized by markedly decreased bone mineral density (BMD), is a common U.S. health problem—10.3% of adults over age 50 years have osteoporosis at the femoral neck or lumbar spine, including 15.4% of women and 4.3% of men.^{65,66} The prevalence increases with age and varies by race/ethnicity: Mexican-American (13.4%) and non-Hispanic white (10.2%) adults have the highest prevalence, while non-Hispanic blacks (4.9%) have the lowest. Half of all postmenopausal women sustain an osteoporosis-related fracture during their lifetime; 25% develop vertebral deformities; and 15% suffer hip fractures that increase risk of chronic pain, disability, loss of independence, and mortality.⁶⁷

Each year in the United States, more than 2 million fractures are attributed to osteoporosis, leading to over 400,000 hospitalizations and nearly 200,000 nursing home admissions.⁶⁸ In the year following a hip fracture, more than half of the patients become less independent and between 20% and 30% die.⁶⁵ Although most osteoporotic fractures occur in women, men over 60 years have a one in four lifetime risk of fracture and are more likely than women to die in the year following a hip fracture.⁶⁹ Over 40% of adults age ≥ 50 years are estimated to have *osteopenia*, defined as lower-than-normal BMD not meeting criteria for osteoporosis, representing well over 40 million people, including about 17 million men.⁷⁰ The majority of fragility fractures actually occur among osteopenic adults. Box 23-20 shows common risk factors for osteoporosis.

Box 23-20. Risk Factors for Osteoporosis

- Postmenopausal status in women
- Age ≥ 50 yrs
- Prior fragility fracture
- Low body mass index
- Low dietary calcium
- Vitamin D deficiency
- Tobacco and excessive alcohol use
- Immobilization
- Inadequate physical activity
- Osteoporosis in a first-degree relative, particularly with history of fragility fracture
- Clinical conditions such as thyrotoxicosis, celiac sprue, IBD, cirrhosis, chronic renal disease, organ transplantation, diabetes, HIV, hypogonadism, multiple myeloma, anorexia nervosa, and rheumatologic and autoimmune disorders
- Medications such as oral and high-dose inhaled corticosteroids, anticoagulants (long-term use), aromatase inhibitors for breast cancer, methotrexate, selected antiseizure medications, immunosuppressive agents, proton-pump inhibitors (long-term use), and androgen deprivation therapy for prostate cancer

Screening Recommendations. The U.S. Preventive Services Task Force (USPSTF) gives a grade B recommendation supporting osteoporosis screening for women age ≥ 65 years and for younger women whose 10-year fracture risk equals or exceeds that of an average-risk 65-year-old white woman.⁶⁵ The USPSTF found that evidence about risks and benefits for men is insufficient (I statement) for recommending routine screening. However, the National Osteoporosis Foundation recommends screening all men age 70 and older and selectively screening men ages 50 to 69 based on risk factor profiles.⁶⁸

Measuring Bone Density. Bone strength depends on bone quality, bone density, and overall bone size. Because there is no direct measure of bone strength, BMD—which provides roughly 70% of bone strength—is used as a reasonable surrogate. Dual-energy x-ray absorptiometry (DEXA) scanning of

the lumbar spine and femoral neck is the optimal standard for measuring BMD, diagnosing osteoporosis, and guiding treatment decisions. DEXA measurement of BMD at the femoral neck is considered the best predictor of hip fracture.

Bone mass peaks by age 30 years. Bone loss from age-related declines in estrogen and testosterone is initially rapid, then slows and becomes continuous.

The World Health Organization (WHO) scoring criteria for *T scores* and *Z scores*, measured in standard deviations (SDs), are used worldwide (Box 23-21). A 1.0 SD decrease in BMD is associated with a twofold increased risk for a fragility fracture.

Box 23-21. World Health Organization Bone Density Criteria

- **Osteoporosis:** T score < -2.5 (>2.5 SDs below the young adult mean)
- **Osteopenia:** T score between -1.0 and -2.5 (1.0 to 2.5 SDs below the young adult mean)

Bone densitometry scoring also includes Z scores representing comparisons with age-matched controls. These measurements are useful for determining whether bone loss is caused by an underlying disease or condition.

Assessing Fracture Risk. The USPSTF recommends using the Fracture Risk Assessment (FRAX[®]) calculator. The FRAX[®] calculator generates a 10-year osteoporotic fracture risk based on age; gender; weight; height; parental hip fracture history; use of glucocorticoids; presence of RA or conditions associated with secondary osteoporosis; current tobacco use; heavy alcohol use; and, when available, femoral neck BMD. The FRAX[®] calculator also provides a 10-year hip fracture risk. The website for the FRAX[®] calculation tool is <https://www.sheffield.ac.uk/FRAX/>. FRAX[®] has been validated for black/African American, Hispanic, and Asian women in the United States and has calculated fracture risks that are continent- and country-specific.

A previous low-impact fracture from standing height or lower is the greatest risk factor for subsequent fracture.

The USPSTF recommends using a *10-year osteoporotic fracture risk threshold of 8.4%* when considering BMD screening in women ages 50 to 64 years. Screening decisions for women in this age range should account for menopausal status, clinical judgment, and patient preferences and values.⁶⁵

Treating Osteoporosis

Calcium and Vitamin D. *Calcium* is an essential mineral for the development, growth, and maintenance of bone as well as for muscle and vascular function, nerve transmission, and hormonal secretion.⁷¹ Less than 1% of total body calcium is required to support metabolic functions; more than 99% of calcium is stored in the bones and teeth. The body relies on bone tissue, rather than dietary intake, to maintain stable calcium concentrations in blood, muscle, and intracellular fluid. Bone is subject to constant remodeling from calcium deposition and resorption; with aging, resorption exceeds deposition, contributing to osteoporosis.

Humans acquire *vitamin D* from sunlight, food, and dietary supplements.⁷² Vitamin D from the skin and diet is metabolized in the liver to 25-hydroxyvitamin D (25[OH]D), the best determinant of vitamin D status. Serum 25[OH]D is then metabolized in the kidneys to 1,25-dihydroxyvitamin D (1,25[OH]₂D), the most active form of vitamin D. *Without vitamin D, less than 25% of dietary calcium is absorbed.* Parathyroid hormone (PTH) enhances renal tubular absorption of calcium and stimulates the conversion of 25[OH]D to 1,25[OH]₂D. PTH also activates osteoblasts, which lay down new bone matrix, and indirectly stimulates osteoclasts, which dissolve bone matrix.

In 2010, the Institute of Medicine (IOM), now known as the National Academy of Medicine, issued dietary intake recommendations for calcium and vitamin D (Box 23-22).⁷³ The IOM report concluded that serum 25[OH]D levels of 20 ng/mL are sufficient to maintain bone health and warned of potential adverse effects with levels above 50 ng/mL. The IOM found insufficient evidence to establish vitamin D nutritional requirements relating to cardiovascular disease, cancer, diabetes, infections, immune

disorders, and other extraskeletal conditions. Additionally, the USPSTF found insufficient evidence for determining whether benefits outweighed the harms of screening for vitamin D deficiency in asymptomatic adults (I statement).⁷⁴

The USPSTF has made recommendations about vitamin D and calcium supplementation for the primary prevention of fractures. They concluded that evidence was insufficient to assess the benefits and harms of supplementation in community-dwelling premenopausal women or men (I statement). Although evidence for supplementation in postmenopausal women was similarly lacking, the USPSTF did advise against daily supplements with less than 400 International Units of vitamin D₃ or less than 1,000 mg of calcium (grade D).⁶⁸ The USPSTF noted that combined vitamin D and calcium supplementation is associated with an increased risk for kidney stones.

Box 23-22. Recommended Dietary Intakes of Calcium and Vitamin D for Adults (Institute of Medicine 2010)⁷³

Age Group	Calcium (Elemental) mg/d	Vitamin D IU/d
19–50 yrs	1,000	600
51–70 yrs		
Women	1,200	600
Men	1,000	600
71 and older	1,200	800

There are two main forms of calcium supplements, calcium carbonate and calcium citrate.⁷¹ Supplements contain variable amounts of elemental calcium. Calcium carbonate is less expensive and should be consumed with food. Calcium citrate is absorbed more easily in individuals with reduced levels of stomach acid and can be taken with or without food. Calcium absorption depends on the total amount consumed at one time—absorption diminishes at higher doses. Patients taking daily doses $\geq 1,000$ mg should split the amount into two or more doses over the day. Vitamin D supplements

are available in two forms, D₂ (ergocalciferol) and D₃ (cholecalciferol); D₃ increases serum 25(OH)D levels more effectively than D₂.⁷¹

Antiresorptive, Anabolic, and Anti-RANK Ligand Agents.

Antiresorptive agents inhibit osteoclast activity and slow bone remodeling, allowing better mineralization of bone matrix and stabilization of the trabecular microarchitecture.^{59,75} Currently used agents include bisphosphonates and selective estrogen-receptor modulators (SERMs). Bisphosphonates are considered the first-line therapy for osteoporosis. Randomized placebo-controlled trials have shown that bisphosphonates significantly reduce risks for vertebral, nonvertebral, and hip fractures in postmenopausal women, while SERMs have been shown to reduce vertebral fractures. There are no trial data for treating men. Bisphosphonates have been linked to the rare occurrence of osteonecrosis of the jaw and atypical femur fractures, and SERMs increase the risk for thromboembolic events. Estrogen is no longer considered a first-line treatment due to associated risks of breast cancer and vascular thrombosis. Calcitonin is no longer a preferred treatment because it is considered relatively ineffective and has been associated with an overall increased risk for malignancy.

See Chapter 21, Female Genitalia, p. 718, for discussion of hormone replacement therapy.

Anabolic agents such as teriparatide, a PTH analog, stimulate bone formation by acting primarily on osteoblasts but require daily subcutaneous administration and monitoring for hypercalcemia.^{68,75} PTH is reserved for patients with severe osteoporosis (T scores < -3.5 or < -2.5 with a fragility fracture) or those who have failed or not tolerated other therapies. Randomized placebo-controlled trials have shown that PTH treatment significantly reduces radiographic vertebral and nonvertebral fractures in postmenopausal osteoporotic women. Side effects include leg cramps, dizziness, and nausea.

The receptor activator of NFκB ligand (RANKL) inhibitor denosumab is a monoclonal antibody that binds RANKL receptors and blocks osteoclast activity.^{68,75} Randomized placebo-controlled trials have shown that denosumab, which is administered subcutaneously twice yearly, significantly reduces radiographic vertebral, nonvertebral, and hip fractures in

postmenopausal osteoporotic women. Side effects include mild upper gastrointestinal discomfort and increased risk for infection. Discontinuing denosumab is associated with rapid bone loss.

Preventing Falls

Nearly one in three adults over age 65 years reported falling in 2014, but less than half told their health care provider.^{76,77} Falls are the leading cause of fatal and nonfatal injuries among older adults and accounted for over \$50 billion in total medical costs in 2015.^{77,78} Risk factors for falls include increasing age, impaired gait and balance, postural hypotension, loss of strength, medication use, comorbid illnesses, depression, cognitive impairment, environmental hazards, and visual deficits.

The USPSTF gives a grade B recommendation for providing exercise or physical therapy to prevent falls among at-risk community-dwelling adults ages 65 and older.⁷⁸ The USPSTF recommends personalized decision making (grade C) regarding *multifactorial fall-prevention interventions* for at-risk community-dwelling adults ages 65 and older.⁷⁸ This begins with comprehensively assessing modifiable fall risk factors and then offering appropriate multidisciplinary interventions (Box 23-23).^{79,80} The USPSTF recommends against daily vitamin D supplementation to prevent falls (grade D).

Box 23-23. Stopping Elderly Accidents, Deaths, and Injuries (STEADI) Initiative: Key Features for Clinical Practice^{79–81}

- Screen *all* community-dwelling older adults about risk for falls.
 - “Did you fall in the past year?” If yes, how many times? “Were you injured?”
 - “Do you feel unsteady when standing or walking?”
 - “Do you worry about falling?”
- Do a gait, strength, and balance assessment with the Timed Get Up and Go test in patients if they say yes to any question.
- *Identify high-risk older adults*, namely, those with a gait, strength, or balance problem and at least two falls or at least

one fall with an injury.

- In *high-risk older adults*, conduct a multifactorial risk assessment, including:
 - Review of the *Stay Independent* brochure (available at <https://www.cdc.gov/steady/pdf/STEADI-Brochure-StayIndependent-508.pdf>)
 - A falls history and medication review
 - Physical examination including assessment of visual acuity, postural dizziness/hypotension, a cognitive screen, inspection of the feet and use of footwear, and use of mobility aids
- Implement individualized interventions, including physical therapy and follow-up in 30 days.

Table 23-1. Patterns of Pain in and Around the Joints

Problem	Process	Common Locations	Pattern of Spread	Onset	Progression and Duration	Associated Symptoms			
						Swelling	Redness, Warmth, and Tenderness	Stiffness	Generalized Symptoms
Rheumatoid Arthritis ^{4,14}	Chronic inflammation of <i>synovial membranes</i> with secondary erosion of adjacent cartilage and bone and damage to ligaments and tendons	Hands—Initially small joints (PIP and MCP joints), feet (MTP joints), wrists, knees, elbows, ankles	Symmetrically additive; progresses to other joints while persisting in initial joints	Usually insidious; human leukocyte antigen (HLA) and non-HLA genes account for >50% of risk of disease; involves proinflammatory cytokines	Often chronic (in >50%), with remissions and exacerbations	Frequent swelling of synovial tissue in joints or tendon sheaths; also subcutaneous nodules	Tender, often warm, but seldom red	Prominent, often for an hour or more in the mornings, also after inactivity	Often develops; affected by associated joint contractures and subluxation, bursitis, and tendinopathy
Osteoarthritis (Degenerative Joint Disease) ⁹	Degeneration and progressive loss of joint cartilage from mechanical stress, with damage to underlying bone and formation of new bone at the cartilage margins	Knees, hips, hands (distal, sometimes PIP joints), cervical and lumbar spine, and wrists (first carpometacarpal joint); also joints previously injured or diseased	Additive; however, may involve only one joint	Usually insidious; genetics may account for >50% of risk of disease; repetitive injury and obesity increase risk; surgical intervention is also a risk factor	Slowly progressive with temporary exacerbations after periods of overuse	Small joint effusions may be present, especially in the knees; also bony enlargement	Possibly tender, seldom warm, and rarely red. Inflammation may accompany disease flares and progression	Frequent but brief (usually 5–10 min) in the morning and after inactivity	Often develops
Gouty Arthritis ^{4,12} <i>Acute Gout</i>	An inflammatory reaction to microcrystals of monosodium urate	Base of the big toe (the first MTP joint), the instep or dorsa of feet, the ankles, knees, and elbows	Usually confined to one joint	Sudden; often at night; often after injury, surgery, fasting, or excessive food or alcohol intake	Occasional isolated attacks lasting days up to 2 wks; they may get more frequent and severe, with persisting symptoms	Present, within and around the involved joint, usually in men (have higher serum urate levels); often polyarticular later in course	Exquisitely tender, hot, and red	Not evident	Motion is limited primarily by pain
Chronic Tophaceous Gout	Multiple local accumulations of sodium urate in the joints and other tissues (tophi), with or without inflammation	Feet, ankles, wrists, fingers, and elbows	Additive, not as symmetric as RA	Gradual development of chronicity with repeated attacks	Chronic symptoms with acute exacerbations	Present as tophi in joints, bursae, and subcutaneous tissues; check ears and extensor surfaces for tophi	Tenderness, warmth, and redness may be present during exacerbations	Present	Present
Polymyalgia Rheumatica ²	A disease of unclear etiology in people older than age 50 yrs, especially women; overlaps with giant cell arteritis	Muscles of the hip, shoulder girdle, and neck; symmetric	Shifts unpredictably or worsens in response to immobility, excessive use, or exposure to cold	Insidious or abrupt, even appearing overnight	Chronic but ultimately self-limiting	Swelling and edema may be present over dorsum of hands, wrists, feet	Muscles often tender, but not warm or red	Prominent, especially in the morning	Pain restricts movement, especially in shoulders
Fibromyalgia Syndrome ¹⁴	Widespread musculoskeletal pain and tender points; Central pain sensitivity syndrome that may involve aberrant pain signaling and amplification	Multiple specific and symmetric “tender points”; often unrecognized until examined, especially in the neck, shoulders, hands, low back, and knees	Shifts unpredictably or worsens in response to immobility, excessive use, or exposure to cold	Variable	Chronic, with “ups and downs”	None	Multiple specific and symmetric tender “trigger points”; often not recognized until the examination	Present, especially in the morning—often confused with inflammatory conditions	Absent, though stiffness is greater at the extremes of movement

Table 23-2. Systemic Manifestations of Musculoskeletal Disorders

Musculoskeletal Disorder	Associated Systemic Manifestation
Systemic lupus erythematosus	Butterfly (malar) rash on the cheeks
Psoriatic arthritis	Scaly plaques, especially on extensor surfaces, and pitted nails
Dermatomyositis	Heliotrope rash on the upper eyelid
Gonococcal arthritis	Papules, pustules, or vesicles with reddened bases on the distal extremities
Lyme disease (erythema chronicum migrans)	Expanding erythematous “target” or “bull’s eye” patch early in an illness
Sarcoidosis, Behçet disease (erythema nodosum) ^{83,84}	Painful subcutaneous nodules especially in pretibial area
Vasculitis	Palpable purpura
Serum sickness, drug reaction	Hives
Reactive arthritis (often with urethritis and/or uveitis)	Erosions or scaling on the penis and crusted scaling papules on the soles and palms
Arthritis of rubella	Maculopapular rash
Dermatomyositis, systemic sclerosis	Nailfold capillary changes
Hypertrophic osteoarthropathy	Clubbing of the fingernails (see p. 325)
Reactive arthritis, Behçet syndrome, ^{83,84} ankylosing spondylitis	Red, burning, and itchy eyes (conjunctivitis), eye pain and blurred vision (uveitis)
RA, IBD, vasculitis	Scleritis
Acute rheumatic fever or gonococcal arthritis	Preceding sore throat
RA (usually painless); Behçet disease	Oral ulcerations
RA; systemic sclerosis	Pneumonitis; interstitial lung disease
IBD, scleroderma, reactive arthritis from <i>Salmonella</i> , <i>Shigella</i> , <i>Yersinia</i> , <i>Campylobacter</i>	Diarrhea, abdominal pain, cramping
Reactive arthritis, gonococcal arthritis	Urethritis

Lyme disease with central nervous system involvement

Mental status change, facial or other weakness, sensory changes, radicular pain

IBD, inflammatory bowel disease; RA, rheumatoid arthritis.

Table 23-3. Pains in the Neck

Patterns	Possible Causes	Physical Signs
Mechanical Neck Pain		
Aching pain in the cervical paraspinal muscles and ligaments with associated muscle spasm and stiffness and tightness in the upper back and shoulder, lasting up to 6 wks. No associated radiation, paresthesias, or weakness. Headache may be present.	Mechanism poorly understood, possibly sustained muscle contraction in the setting of weakness and poor biomechanics. Associated with poor posture, stress, poor sleep, poor head position during activities such as computer use, watching television, and driving.	Local muscle tenderness, pain on movement. No neurologic deficits. Possible trigger points in fibromyalgia. Torticollis if prolonged abnormal neck posture and muscle spasm.
Mechanical Neck Pain—Whiplash/Cervical Strain^{11,12}		
Mechanical neck pain with aching paracervical pain and stiffness, often beginning the day after injury. Occipital headache, dizziness, malaise, and fatigue may be present. Chronic whiplash syndrome if symptoms last more than 6 mo (20–40% of injuries).	Musculoligamentous sprain or strain from forced hyperflexion/hyperextension injury to the neck, as in rear-end collisions.	Localized paracervical tenderness, decreased neck range of motion, perceived weakness of the upper extremities. Causes of cervical cord compression such as fracture, herniation, head injury, or altered consciousness are excluded.
Cervical Radiculopathy—From Nerve Root Compression^{11,12}		
Sharp burning or tingling pain in the neck and one arm, with associated	Dysfunction of cervical spinal nerve, nerve roots, or both from foraminal encroachment of the spinal nerve (~75%) or	C7 nerve root affected most often (45%–60%), with weakness in triceps and finger flexors and extensors. C6 nerve

paresthesias and/or weakness that follow a neurologic (dermatomal/myotomal) pattern.	herniated cervical disc (~25%). Rarely from tumor, syrinx, or multiple sclerosis. Mechanisms may involve hypoxia of the nerve root and dorsal ganglion and release of inflammatory mediators.	root involvement also common, with weakness in biceps, brachioradialis, wrist extensors.
--	---	--

Cervical Myelopathy—From Cervical Cord Compression^{11,12}

Neck pain with bilateral weakness and paresthesias in both upper and lower extremities, often with urinary frequency. Hand clumsiness, palmar paresthesias, and gait changes may be subtle. Neck flexion often exacerbates symptoms.	Usually from cervical <i>spondylosis</i> , defined as cervical degenerative disc disease from spurs, degenerative thickening of the ligamentum flavum, and/or disc herniation; also from cervical stenosis from osteophytes, ossification of ligamentum flavum, and <i>RA</i> . Large central or paracentral disc herniation may also compress cord.	Hyperreflexia; clonus at the wrist, knee, or ankle; extensor plantar reflexes (positive Babinski signs); positive Hoffman sign; and gait disturbances. May also see <i>Lhermitte sign</i> : neck flexion with resulting sensation of electrical shock radiating down the spine. Confirmation of cervical myelopathy warrants urgent neck immobilization and neurosurgical evaluation.
--	--	---

Table 23-4. Low Back Pain

Patterns	Possible Causes	Physical Signs
----------	-----------------	----------------

Mechanical Low Back Pain^{13–15,61,85}

Aching pain in the lumbosacral area; may radiate into the buttock or posterior thigh. Signifies anatomic or functional abnormality in absence of neoplastic, infectious, or inflammatory disease. Usually acute (<3 mo), idiopathic, benign, and self-limiting. Represents 97% of symptomatic low back pain. Commonly work related and occurring in patients 30–50 yrs. Risk factors include	Often arises from muscle and ligament injuries (~70%) in the setting of underlying weakness and poor biomechanics. Can be age-related intervertebral disc or facet disease (~4%). Causes also include herniated disc (~4%), spinal stenosis (~3%), compression fractures (~4%), and spondylolisthesis (2%).	Paraspinal muscle or facet tenderness, pain with back movement, loss of normal lumbar lordosis. Motor, sensory, and reflex findings are normal. In osteoporosis, check for thoracic kyphosis, percussion tenderness over a spinous process, or fractures in the thoracic spine or hip. ⁸⁶
--	---	--

heavy lifting, poor conditioning and obesity.

Sciatica (Radicular Low Back Pain)^{13,15,23}

Shooting pain often below the knee, commonly into the lateral leg (L5) or posterior calf (S1). Typically accompanies low back pain, often with associated paresthesias and weakness. Bending, sneezing, coughing, straining during bowel movements can worsen the pain.

When the sciatic nerve is irritated by the piriformis muscle, it is termed *piriformis syndrome*.

Sciatic pain is sensitive, ~95%, and specific, ~88%, for disc herniation. Usually from herniated intervertebral disc with compression or traction of nerve root(s) in people ages 50 yrs or older. L5 and S1 roots are involved in ~95% of disc herniations; root or spinal cord compression from neoplastic conditions in fewer than 1% of cases. Tumor or midline disc herniation may cause bowel or bladder dysfunction with leg weakness called *cauda equina syndrome* (S2–S4) because it compresses the cauda equina.

Calf wasting, weak ankle dorsiflexion, absent ankle jerk, positive crossed straight-leg raise (pain in affected leg when healthy leg tested). May see decreased or increased reflexes depending on the level of herniation, but most commonly decreased. Negative straight-leg raise makes diagnosis unlikely. Ipsilateral straight-leg raise sensitive, about 65%–98%, but not specific, about 10%–60%.

In piriformis syndrome the hallmark is marked tenderness over the piriformis in the buttock as the sciatic nerve crosses near or through it. Symptoms may be reproduced with *FAIR* or sometimes *FADIR* test (**F**lexion, **A**dduction, **I**nternal **R**otation)

Lumbar Spinal Stenosis^{87,88}

Neurogenic claudication with gluteal and/or lower extremity pain and/or fatigue that may occur with or without back pain. Pain is provoked by lumbar extension (as in walking uphill) due to reduced space in the lumbar spine from degenerative changes in the spinal canal. Positive LR is >6.0 if pain is absent when seated,

Arises from hypertrophic degenerative disease of one or more vertebral facets and thickening of the ligamentum flavum, causing narrowing of the spinal canal centrally or in lateral recesses. More common after age 60 yrs.

Posture may be flexed forward to reduce symptoms, with lower extremity weakness and hyporeflexia. Thigh pain typically occurs after 30 sec of lumbar extension. Straight-leg raise is usually negative.

improved with bending forward, or present in both buttocks and legs. Positive LR is <4.0 if gait is wide-based and Romberg test is abnormal.

Chronic Stiffness^{38,89}

Back Ankylosing spondylitis, an inflammatory polyarthritis, most common in men younger than 40 yrs. Diffuse idiopathic hyperostosis (*DISH*) affects men more than women, usually age ≥50 yrs. OA is also possible.

Findings depend on the underlying etiology. Decreased range of motion in the spine (flexion, extension, rotation).

Nocturnal Back Pain, Unrelieved by Rest¹³

Consider metastatic malignancy to the spine from cancer of the prostate, breast, lung, thyroid, and kidney, and multiple myeloma.

Loss of the normal lumbar lordosis, muscle spasm, limited anterior and lateral flexion. Lateral immobility of the spine, especially in thoracic area improves with exercise. Pain with percussion over the spine.

Pain Referred from the Abdomen or Pelvis

Usually a deep, aching pain; the level varies with the source. Accounts for ~2% of low back pain.

Peptic ulcer, pancreatitis, pancreatic cancer, chronic prostatitis, endometriosis, dissecting aortic aneurysm, retroperitoneal tumor, and other causes.

Variable with the source. Local vertebral tenderness may be present. Spinal movements are not painful, and range of motion is not affected. Look for signs of the primary disorder.

Table 23-5. Painful Shoulders



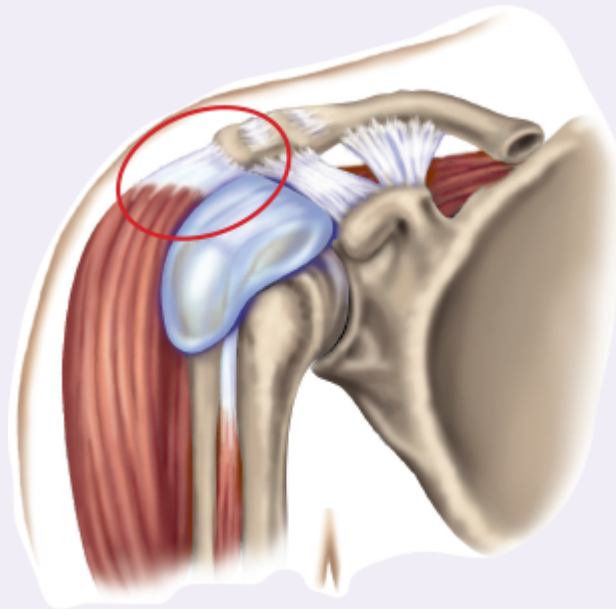

Rotator Cuff Tendinitis (Impingement Syndrome)

Repeated shoulder motion, for example, from throwing or swimming, can cause edema and hemorrhage followed by inflammation, most commonly involving the supraspinatus tendon. Acute, recurrent, or chronic pain may result, often aggravated by activity. Patients report sharp catches of pain, grating, and weakness when lifting the arm overhead. When the supraspinatus tendon is involved, *tenderness is maximal just below the tip of the acromion*. In older adults, bone spurs on the undersurface of the acromion may contribute to symptoms.



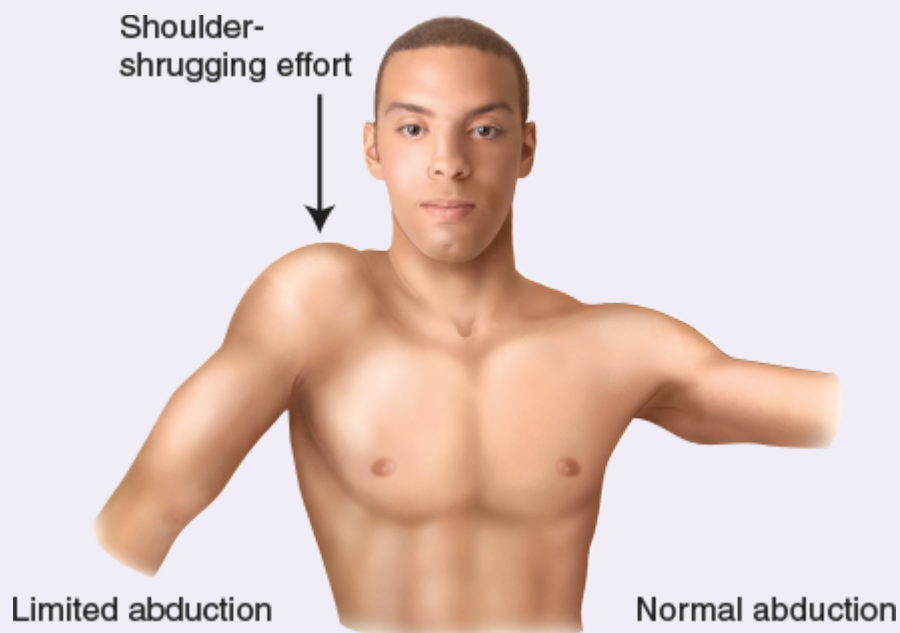

Rotator Cuff Tears

The rotator cuff muscles and tendons compress the humeral head into the concave glenoid fossa and strengthen arm movement—the subscapularis in internal rotation, the supraspinatus in elevation, and the infraspinatus and teres minor in external rotation. Injury from a fall, trauma, or repeated impingement against the acromion and the coracoacromial ligament may cause a partial- or full-thickness tear of tendons in the rotator cuff, especially in older patients. Patients complain of chronic shoulder pain, night pain, or catching and grating when raising the arm overhead. Weakness or tears of the tendons usually start in the supraspinatus tendon and progress posteriorly and anteriorly. Look for atrophy of the deltoid, supraspinatus, or infraspinatus muscles related to disuse from pain or retraction in the setting of a complete tear. Palpate anteriorly over the anterior greater tuberosity of the humerus to check for a defect in muscle attachment and below the acromion for crepitus during arm rotation. In a complete tear, active abduction and forward flexion at the glenohumeral joint are severely impaired, producing a characteristic shrug of the shoulder when trying to raise the arm and a positive “drop arm” test when trying to lower the arm (see p. 770).



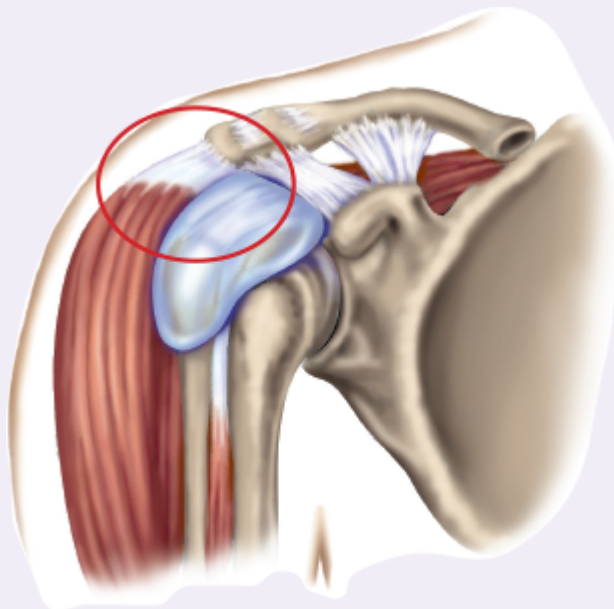

Calcific Tendinitis

Calcific tendinitis is a degenerative process in the tendon associated chronic tendon injury with improper healing that leads to the deposition of calcium salts. The supraspinatus tendon is usually involved. Acute disabling attacks of shoulder pain may occur, usually in patients ages ≥ 30 yrs, especially in women. The arm is held close to the side, and all motions are severely limited by pain. Tenderness is maximal below the tip of the acromion when the supraspinatus is involved. The subacromial/subdeltoid bursa, which overlies the supraspinatus tendon, may also be inflamed. Chronic less severe pain may also occur.



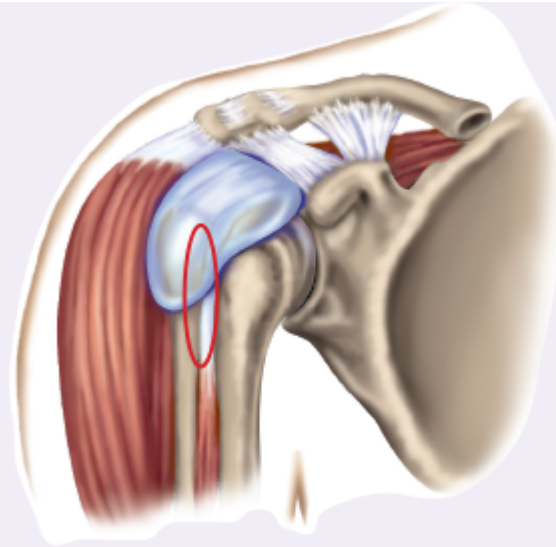

Bicipital Tendinitis

Inflammation of the long head of the biceps tendon and tendon sheath causes anterior shoulder pain resembling and often coexisting with rotator cuff tendinitis. Both conditions may involve impingement injury. Tenderness is maximal in the bicipital groove. Externally rotate and abduct the arm to separate this area from the subacromial tenderness of supraspinatus tendinitis. With the patient's arm at the side, elbow flexed to 90°, ask the patient to supinate the forearm against your resistance. Increased pain in the bicipital groove confirms this condition. Pain during resisted forward flexion of the shoulder with the elbow extended ("Speed's test") is also characteristic.



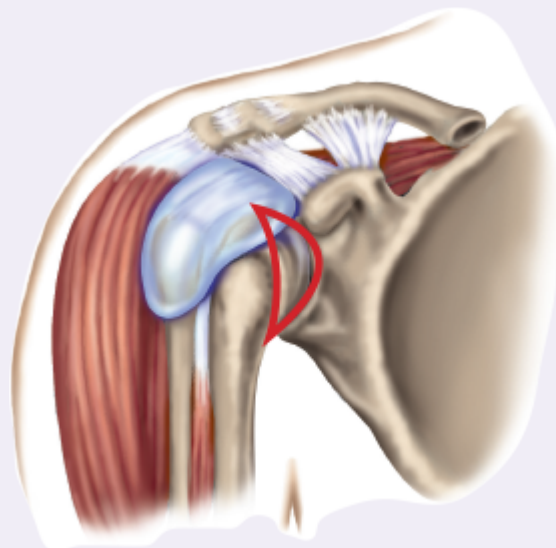

Adhesive Capsulitis (Frozen Shoulder)

Adhesive capsulitis refers to fibrosis of the glenohumeral joint capsule, manifested by diffuse, dull, aching pain in the shoulder and progressive restriction of active and passive range of motion, especially in external rotation, with localized tenderness. The condition is usually unilateral and occurs in people ages 40–60 yrs. There is often an antecedent

disorder of the shoulder or another condition (such as myocardial infarction) that has decreased shoulder movements. The disorder may take 6 mo to 2 yrs to resolve. Stretching exercises and steroid injection may help.



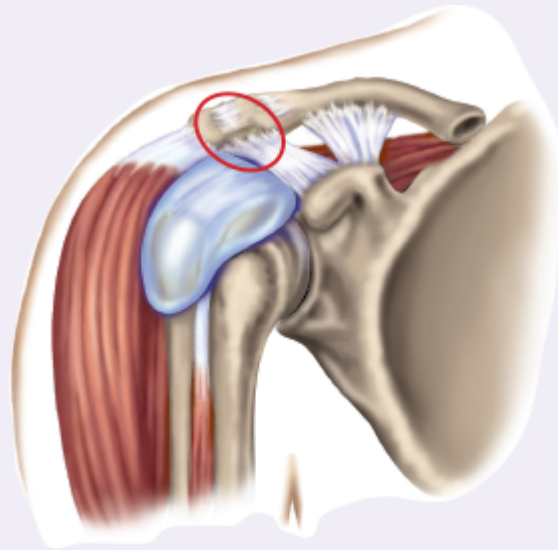

Acromioclavicular Arthritis

Acromioclavicular arthritis is relatively common, usually arising from prior direct injury to the shoulder girdle with resulting degenerative changes. Tenderness is localized over the acromioclavicular joint. Patients report pain with movements of the scapula and arm abduction. The cross-arm test may be positive.



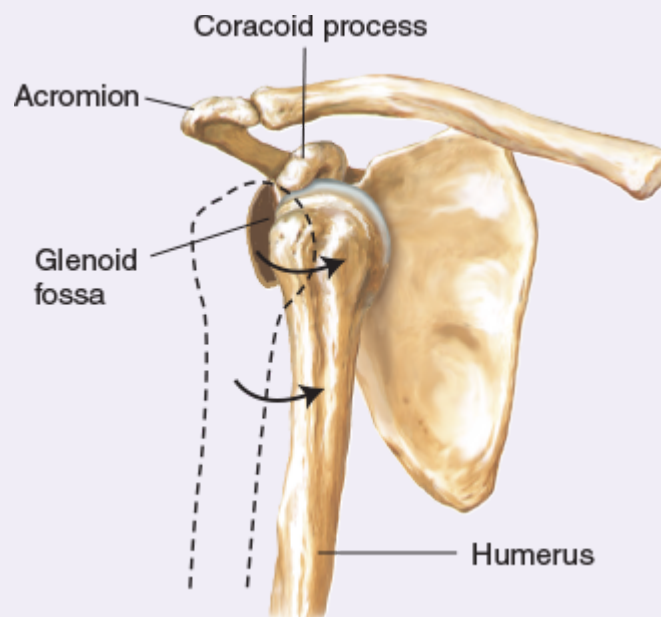

Anterior Dislocation of the Humerus

Shoulder instability from anterior subluxation or dislocation of the humerus usually results from a fall or forceful throwing motion. Recurrent episodes can become common unless

treated or the precipitating motion avoided. The shoulder seems to “slip out of the joint” when the arm is abducted and externally rotated, causing a positive apprehension test for anterior instability when the examiner places the arm in this position. Any shoulder movement may cause pain, and patients hold the arm in a neutral position. The rounded lateral aspect of the shoulder appears flattened. Dislocations may also be inferior, posterior (relatively rare), and multidirectional.

Table 23-6. Swollen or Tender Elbows



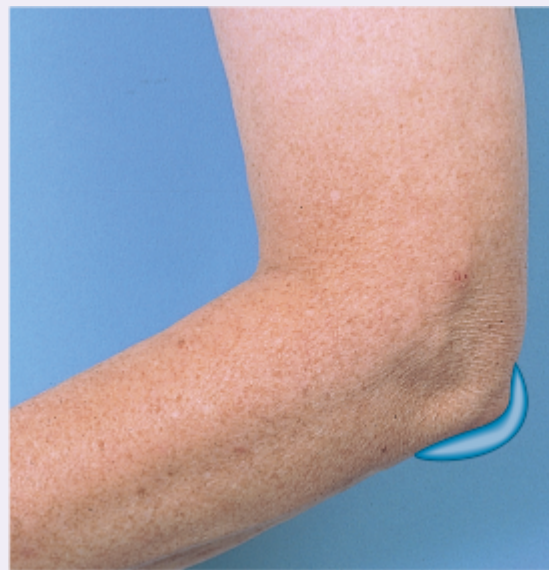

Olecranon
bursitis

Olecranon Bursitis

Swelling and inflammation of the olecranon bursa may result from trauma, gout, or rheumatoid arthritis (RA). The swelling is superficial to the olecranon process and may reach 6 cm in diameter. Consider aspiration for both diagnosis and symptomatic relief.



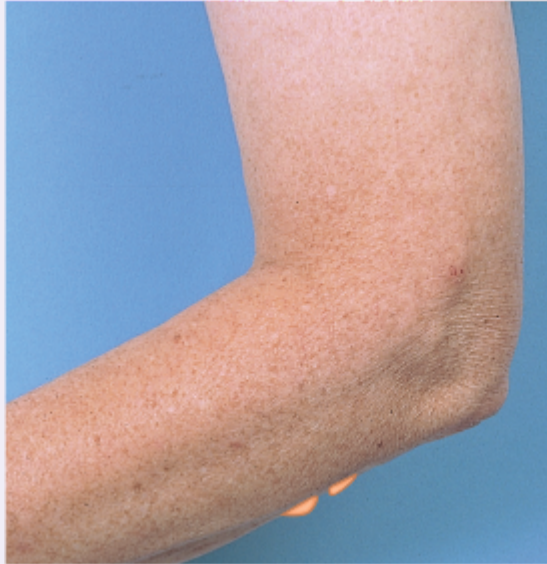

Rheumatoid
nodules

Rheumatoid Nodules

Subcutaneous nodules may develop at pressure points along the extensor surface of the ulna in patients with RA or acute rheumatic fever. They are firm and nontender. They are not attached to the overlying skin but may be attached to the underlying periosteum. They can develop in the area of the olecranon bursa, but often occur more distally.



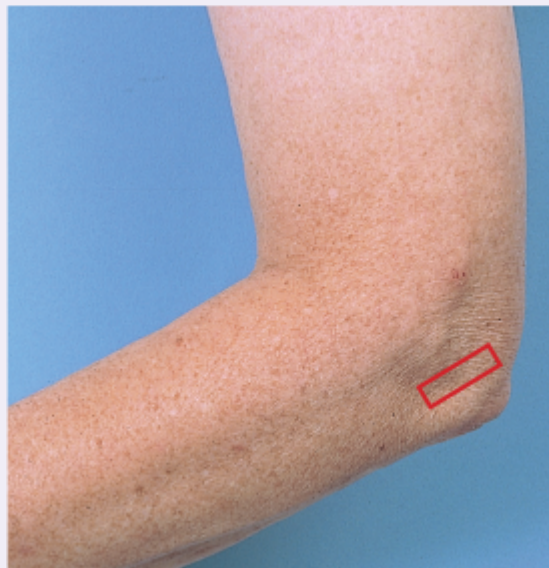

Arthritis

Arthritis of the Elbow

Synovial inflammation or fluid is felt best in the grooves between the olecranon process and the epicondyles on either side. Palpate for a boggy, soft, or fluctuant swelling and for tenderness. Causes include RA, gout and pseudogout, osteoarthritis, and trauma. Patients report pain, stiffness, and restricted motion.



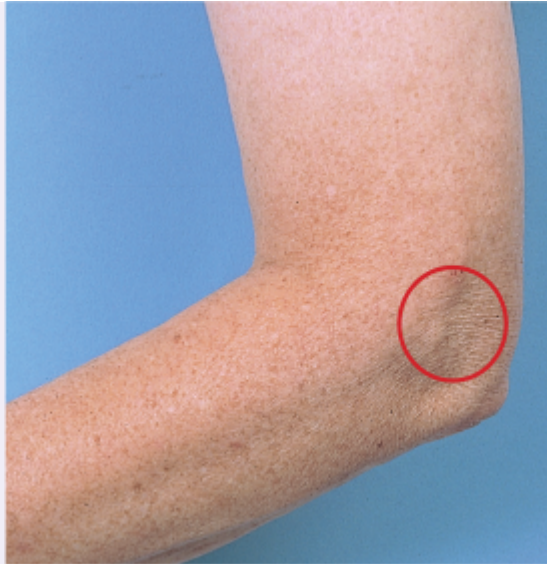

Epicondylitis

Epicondylitis

Lateral epicondylitis (tennis elbow) follows repetitive extension of the wrist or pronation–supination of the forearm. Pain and tenderness develop 1 cm distal to the lateral epicondyle and possibly in the extensor muscles close to it. The pain is most often caused by chronic tendinosis of the extensor carpi radialis brevis. When the patient tries to extend the wrist against resistance, pain increases.

Medial epicondylitis (pitcher's, golfer's, or Little League elbow) follows repetitive wrist flexion such as throwing. Tenderness is maximal just lateral and distal to the medial epicondyle. Wrist flexion against resistance increases the pain. The pain is most often caused by tendinosis of the pronator teres or flexor carpi radialis.

Table 23-7. Arthritis in the Hands



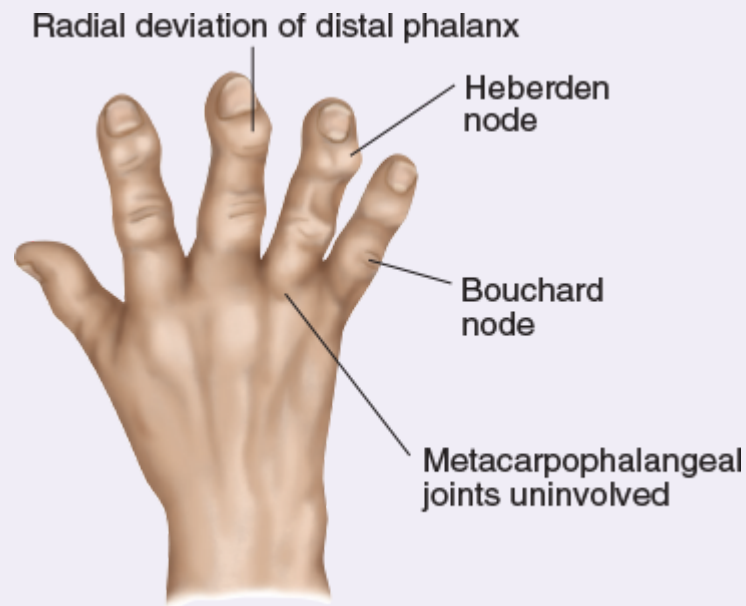

Osteoarthritis (Degenerative Joint Disease)

Heberden nodes on the dorsolateral aspects of the distal interphalangeal (DIP) joints from bony overgrowth of osteoarthritis (OA). Usually hard and painless, they affect middle-aged or older adults and are often associated with arthritic changes in other joints. Flexion and deviation deformities may develop. *Bouchard nodes* on the proximal interphalangeal (PIP) joints are less common. The metacarpophalangeal (MCP) joints are generally spared.



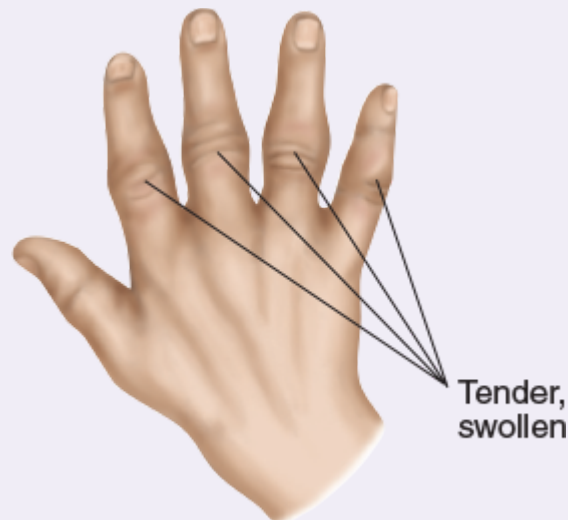

Acute Rheumatoid Arthritis

Tender, painful, stiff joints in *RA*, usually with symmetric involvement on both sides of the body. The DIP, MCP, and wrist joints are the most frequently affected. Note the fusiform or spindle-shaped swelling of the PIP joints in acute disease.



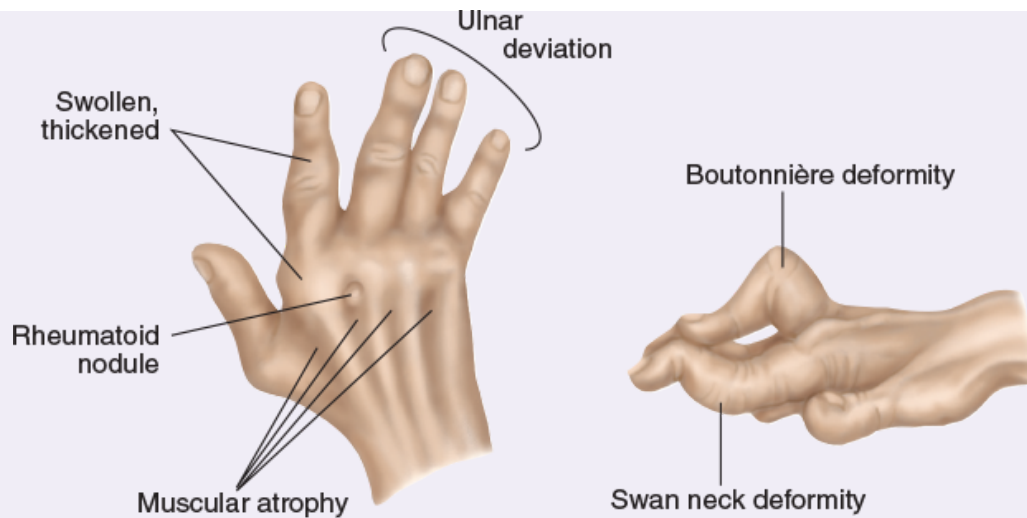

Chronic Rheumatoid Arthritis

In chronic disease, note the swelling and thickening of the MCP and PIP joints. Range of motion becomes limited, and fingers may deviate toward the ulnar side. The interosseous muscles atrophy. The fingers may show “*swan neck*” deformities (hyperextension of the PIP joints with fixed flexion of the DIP joints) related to inflammatory destruction of the joints and supporting ligaments. Less common is a *boutonnière deformity* (persistent flexion of the PIP joint with hyperextension of the DIP joint). Rheumatoid nodules are seen in the acute or the chronic stage.



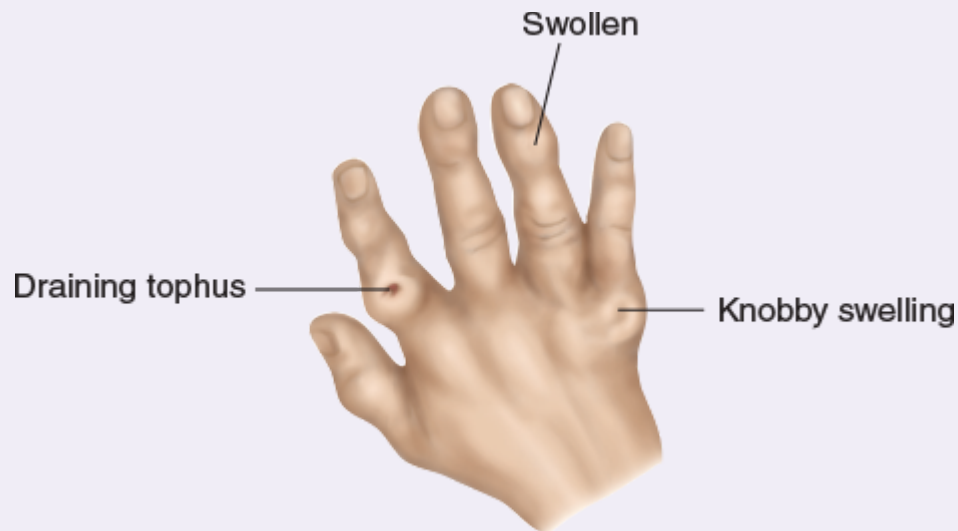

Chronic Tophaceous Gout³

Urate crystal deposits, often with surrounding inflammation, cause deformities in subcutaneous tissues, bursae, cartilage, and subchondral bone that mimic rheumatoid arthritis (RA) and OA. Joint involvement is usually less symmetric than in RA. Acute inflammation may be present. Knobby swellings around the joints ulcerate and discharge white chalk-like urates.

Table 23-8. Swellings and Deformities of the Hands



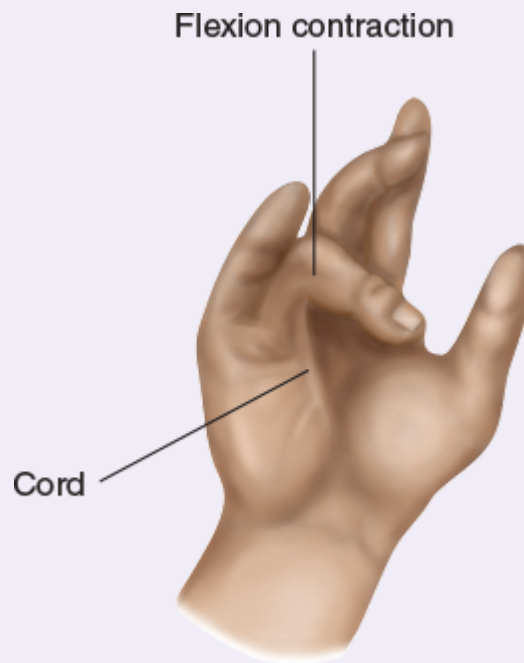

Dupuytren Contracture

The first sign of a Dupuytren contracture is a thickened band overlying the flexor tendon of the fourth finger and possibly the little finger near the distal palmar crease. Subsequently, the skin in this area puckers, and a thickened fibrotic cord develops between the palm and finger. Finger extension is limited, but flexion is usually normal. Flexion contracture of the fingers may gradually develop.



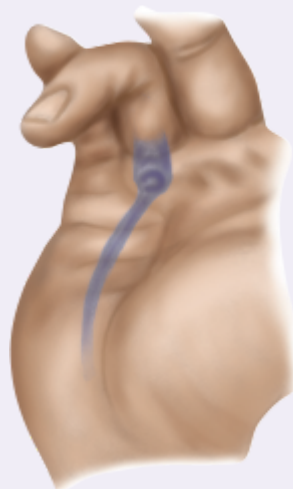

Trigger Finger

Trigger finger is caused by a painless nodule in a flexor tendon in the palm, near the metacarpal head. The nodule is too big to enter easily into the tendon sheath during extension of the fingers from a flexed position. With extra effort or assistance, the finger extends and flexes with a palpable and audible snap as the nodule pops into the tendon sheath. Watch, listen, and palpate the nodule as the patient flexes and extends the fingers.



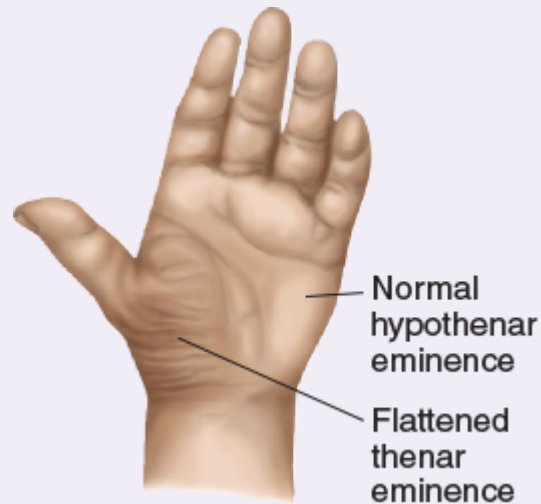

Thenar Atrophy

Thenar atrophy suggests a *median nerve disorder* such as carpal tunnel syndrome (see p. 777). Hypothenar atrophy suggests an ulnar nerve disorder.

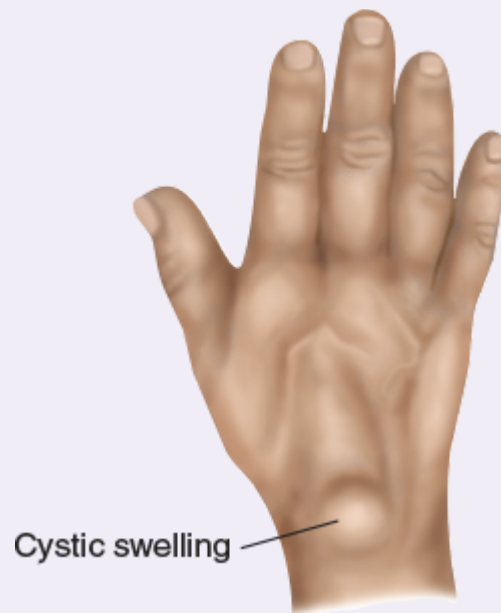

Ganglion

Ganglia are cystic, round, usually nontender swellings along tendon sheaths or joint capsules, frequently at the dorsum of the wrist. The cyst contains synovial fluid arising from

erosion or tearing of the joint capsule or tendon sheath and trapped in the cystic cavity. Flexion of the wrist makes ganglia more prominent if present on the dorsum of the wrist with extension tending to obscure them. Ganglia may also develop on the hands, ankles and feet. They can disappear spontaneously.

Table 23-9. Tendon Sheath, Palmar Space, and Finger Infections



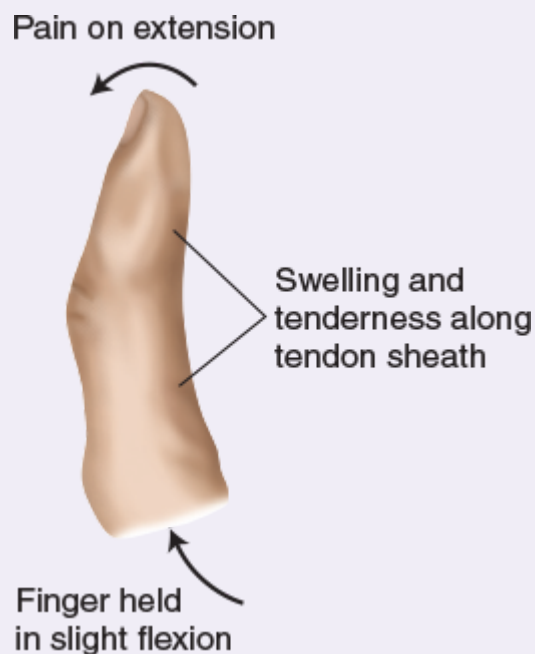

Acute Tenosynovitis

Inflammation of the flexor tendon sheaths, acute tenosynovitis, may follow local injury, overuse, or infection. Unlike arthritis, tenderness and swelling develop not in the joint but along the course of the tendon sheath. In the fingers, this often occurs from the distal phalanx to the level of the metacarpophalangeal joint. The finger is held in slight flexion since finger extension is very painful. Tenosynovitis can result from inflammation related to injury or irritation of the sheath or from infection. Causative infectious agents include *Staphylococcus* and *Streptococcus species*, disseminated gonorrhea, and *Candida albicans*.



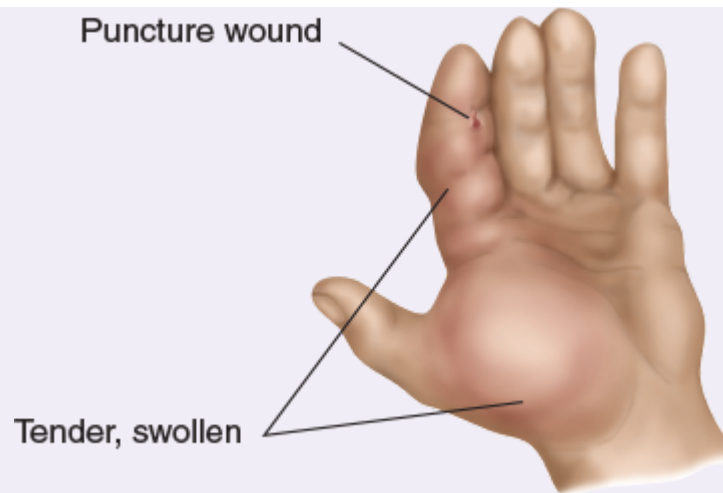

Acute Tenosynovitis and Thenar Space Involvement

Infectious tenosynovitis of the fingers may extend from the tendon sheath into the adjacent fascial spaces within the palm. Infections of the index finger and thenar space are illustrated. Early diagnosis and treatment are important.



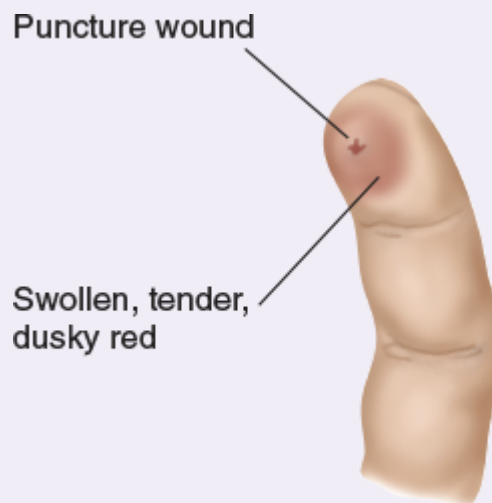

Felon

Injury to the fingertip may result in infection of the enclosed fascial spaces of the distal pulp or phalanx pad of the fingertip, usually from *Staphylococcus aureus*. Severe pain, localized tenderness, swelling, and dusky redness are characteristics. Early diagnosis and treatment, usually incision and drainage, are important for preventing abscess formation. If vesicles are present, consider herpetic whitlow instead, usually seen in health care workers exposed to herpes simplex virus in human saliva (rare when universal precautions are used).

Table 23-10. Abnormalities of the Feet



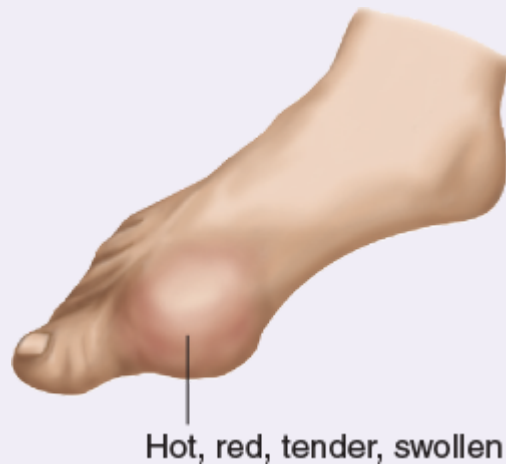

Acute Gouty Arthritis

The metatarsophalangeal joint of the great toe is the initial site of attack in 50% of the episodes of acute gouty arthritis. It is characterized by a very painful and tender, hot, dusky red swelling that extends beyond the margin of the joint. It is easily mistaken for a cellulitis. The ankle, tarsal joints, and knee are also commonly involved.



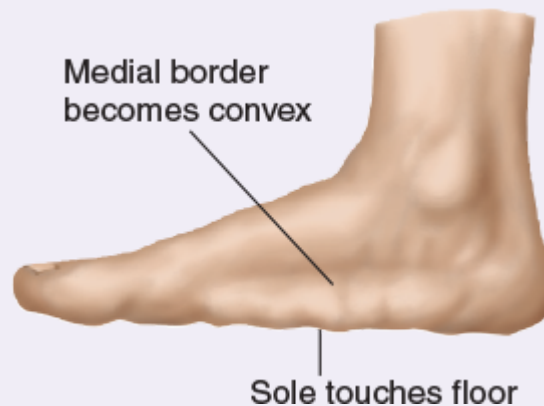

Flat Feet

Signs of flat feet may be apparent only when the patient stands, or they may become permanent. The longitudinal arch flattens so that the sole approaches or touches the floor. The normal concavity on the medial side of the foot becomes convex. Tenderness may be present from the medial malleolus down along the medial plantar surface of the foot. Swelling may develop anterior to the malleoli. Flat feet may be a normal variant or arise from posterior tibial tendon dysfunction, seen in obesity, diabetes, and prior foot injury. Inspect the shoes for excess wear on the inner sides of the soles and heels.



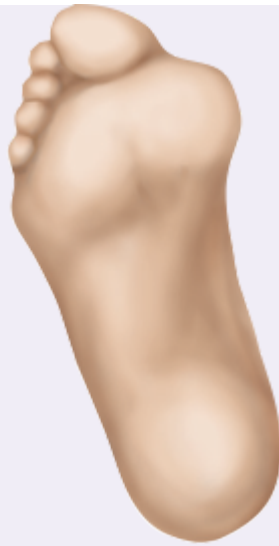

Hallux Valgus

In hallux valgus, there is lateral deviation of the great toe and enlargement of the head of the first metatarsal on its medial side, forming a bursa or bunion. This bursa may become inflamed. Women are 10 times more likely to be affected than men.



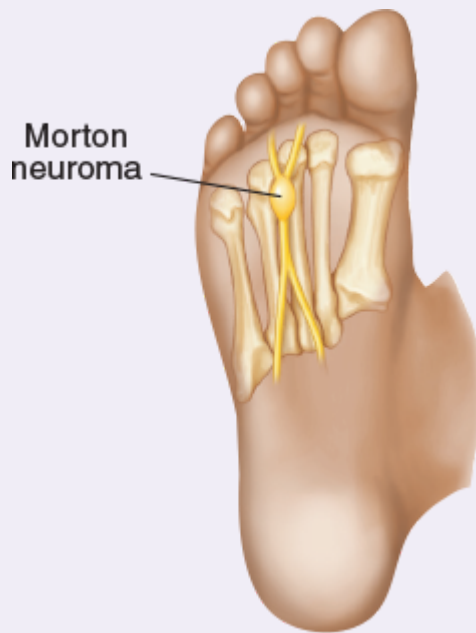

Morton Neuroma

Look for tenderness over the plantar surface between the third and fourth metatarsal heads, from perineural fibrosis of the common digital nerve due to repetitive nerve irritation (not a true neuroma). Check for pain radiating to the toes when you press on the plantar interspace and squeeze the metatarsals with your other hand. Symptoms include hyperesthesia, numbness, aching, and burning from the metatarsal heads into the third and fourth toes.

Table 23-11. Abnormalities of the Toes and Soles



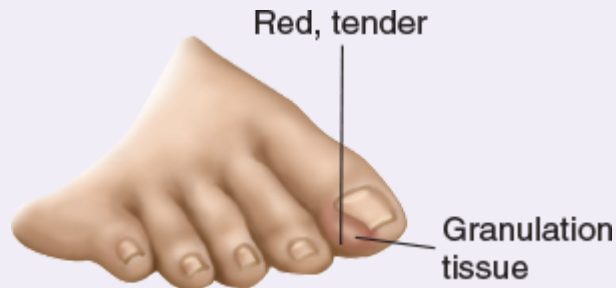

Ingrown Toenail

The sharp edge of a toenail may dig into and injure the lateral nail fold, resulting in inflammation and infection. A tender, reddened, overhanging nail fold, sometimes with granulation tissue and purulent discharge, results. The great toe is most often affected.



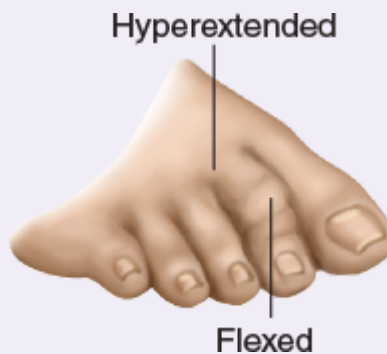

Hammer Toe

Usually involving the second toe, a hammer toe is characterized by hyperextension at the metatarsophalangeal joint with flexion at the proximal interphalangeal (PIP) joint. A corn frequently develops at the pressure point over the PIP joint.



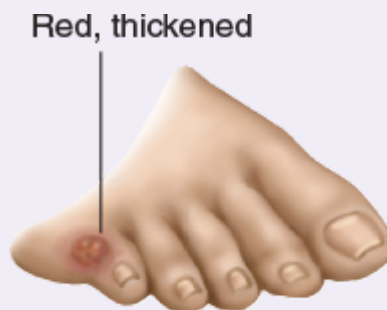

Corn

A corn is a painful conical thickening of skin that results from recurrent pressure on normally thin skin. The apex of the cone points inward and causes pain. Corns characteristically occur over bony prominences such as the fifth toe. When located in moist areas such as pressure points between the fourth and fifth toes, they are called *soft corns*.



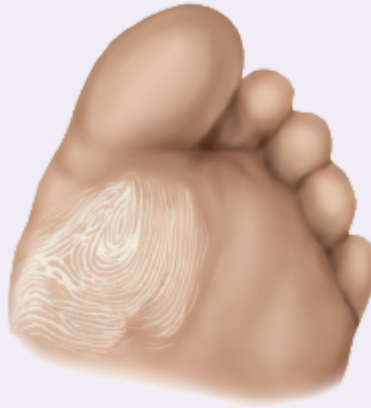

Callus

Like a corn, a callus is an area of greatly thickened skin that develops in a region of recurrent pressure. Unlike a corn, a callus involves skin that is normally thick, such as the sole, and is usually painless. If a callus is painful, suspect an underlying plantar wart.



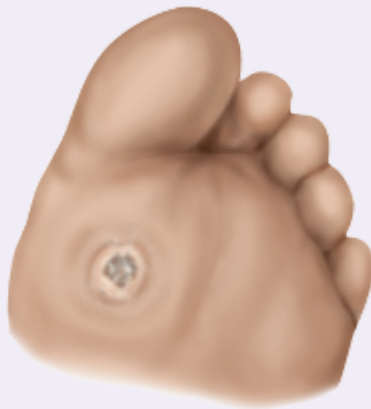

Plantar Wart

A plantar wart is a hyperkeratotic lesion caused by human papillomavirus, located on the sole of the foot. It may look like a callus. Look for the characteristic small dark spots that give a stippled appearance to a wart. Normal skin lines stop at the wart's edge. It is tender if pinched side to side, whereas a callus is tender to direct pressure.



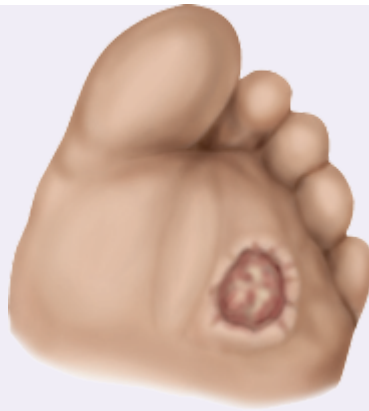

Neuropathic Ulcer

When pain sensation is diminished or absent, as in diabetic neuropathy, neuropathic ulcers may develop at pressure points on the feet. Although often deep, infected, and indolent, they are painless because of the sensory disruption that often leads to their formation. Underlying osteomyelitis and amputation may ensue. Early detection of loss of sensation using a nylon filament is the standard of care in diabetes.

REFERENCES

1. Cush JJ. Chapter 363: Approach to articular and musculoskeletal disorders. In: Jameson JL, Fauci AS, Kasper DL, et al., eds. *Harrison's Principles of Internal Medicine*. 20th ed. New York: McGraw-Hill Education/Medical; 2018.
2. Souza TA. *Differential Diagnosis for the Chiropractor: Protocols and Algorithms*. 5th ed. Burlington, MA: Jones & Bartlett Learning; 2014.
3. American College of Physicians. Approach to the patient with rheumatic disease. In: Collier V, ed. *Rheumatology. Medical Knowledge Self-Assessment Program (MKSAP) 17*. Philadelphia, PA: American College of Physicians; 2015.
4. Pujalte GG, Albano-Aluquin SA. Differential diagnosis of polyarticular arthritis. *Am Fam Physician*. 2015;92(1):35–41.
5. Carpenter CR, Schuur JD, Everett WW, et al. Evidence-based diagnostics: adult septic arthritis. *Acad Emerg Med*. 2011;18(8):781–796.
6. Mead T, Arabindoo K, Smith B. Managing gout: there's more we can do. *J Fam Pract*. 2014;63(12):707–713.
7. Anderson J, Caplan L, Yazdany J, et al. Rheumatoid arthritis disease activity measures: American College of Rheumatology recommendations for use in clinical practice. *Arthritis Care Res (Hoboken)*. 2012;64(5):640–647.
8. Davis JM 3rd, Matteson EL; American College of Rheumatology; European League Against Rheumatism. My treatment approach to rheumatoid arthritis. *Mayo Clin Proc*. 2012;87(7):659–673.
9. Dejaco C, Singh YP, Perel P, et al. 2015 Recommendations for the management of polymyalgia rheumatica: a European League Against Rheumatism/American College of Rheumatology collaborative initiative. *Arthritis Rheumatol*. 2015;67(10):2569–2580.
10. Gelber AC. In the clinic. Osteoarthritis. *Ann Intern Med*. 2014;161(1):ITC1–16.
11. Bono CM, Ghiselli G, Gilbert TJ, et al; North American Spine Society. An evidence-based clinical guideline for the diagnosis and treatment of cervical radiculopathy from degenerative disorders. *Spine J*. 2011;11(1):64–72.
12. Onks CA, Billy G. Evaluation and treatment of cervical radiculopathy. *Prim Care*. 2013;40(4):837–848, vii–viii.
13. Chou R. In the clinic. Low back pain. *Ann Intern Med*. 2014;160(11):ITC6–1.
14. Rozenberg S, Foltz V, Fautrel B. Treatment strategy for chronic low back pain. *Joint Bone Spine*. 2012;79(6):555–559.
15. Ropper AH, Zafonte RD. Sciatica. *N Engl J Med*. 2015;372(13):1240–1248.
16. Wilson CH. Chapter 164: The musculoskeletal examination. In: Walker HK, Hall WD, Hurst JW, eds. *Clinical Methods: The History, Physical, and Laboratory Examinations*. 3rd ed. Boston: Butterworths; 1990. Available at <https://www.ncbi.nlm.nih.gov/books/NBK272/>. Accessed November 8, 2018.

17. Monrad SU, Zeller JL, Craig CL, et al. Musculoskeletal education in US medical schools: lessons from the past and suggestions for the future. *Curr Rev Musculoskelet Med*. 2011;4(3):91–98.
18. Singh JA, Furst DE, Bharat A, et al. 2012 update of the 2008 American College of Rheumatology recommendations for the use of disease-modifying antirheumatic drugs and biologic agents in the treatment of rheumatoid arthritis. *Arthritis Care Res (Hoboken)*. 2012;64(5):625–639.
19. Aletaha D, Neogi T, Silman AJ, et al. 2010 Rheumatoid arthritis classification criteria: an American College of Rheumatology/European League Against Rheumatism collaborative initiative. *Arthritis Rheum*. 2010;62(9):2569–2581.
20. Nagy G, van Vollenhoven RF. Sustained biologic-free and drug-free remission in rheumatoid arthritis, where are we now? *Arthritis Res Ther*. 2015;17:181.
21. Durham J, Newton-John TR, Zakrzewska JM. Temporomandibular disorders. *BMJ*. 2015;350:h1154.
22. Schiffman E, Ohrbach R, Truelove E, et al. Diagnostic Criteria for Temporomandibular Disorders (DC/TMD) for clinical and research applications: recommendations of the International RDC/TMD Consortium Network and Orofacial Pain Special Interest Group. *J Oral Facial Pain Headache*. 2014;28(1):6–27.
23. McGee S. Chapter 55: Examination of the musculoskeletal system—the shoulder. In: *Evidence-based Physical Diagnosis*. 3rd ed. St. Louis, MO: Saunders; 2012.
24. Whittle S, Buchbinder R. In the clinic. Rotator cuff disease. *Ann Intern Med*. 2015;162(1):ITC1–15.
25. Hermans J, Luime JJ, Meuffels DE, et al. Does this patient with shoulder pain have rotator cuff disease?: The Rational Clinical Examination systematic review. *JAMA*. 2013;310(8):837847.
26. Hanchard NC, Lenza M, Handoll HH, et al. Physical tests for shoulder impingements and local lesions of bursa, tendon or labrum that may accompany impingement. *Cochrane Database Syst Rev*. 2013;(4):CD007427.
27. Appleboam A, Reuben AD, Bengner JR, et al. Elbow extension test to rule out elbow fracture: multicentre prospective validation and observational study of diagnostic accuracy in adults and children. *BMJ*. 2008;337:a2428.
28. Darracq MA, Vinson DR, Panacek EA. Preservation of active range of motion after acute elbow trauma predicts absence of elbow fracture. *Am J Emerg Med*. 2008;26(7):779–782.
29. Ahmad Z, Siddiqui N, Malik SS, et al. Lateral epicondylitis: a review of pathology and management. *Bone Joint J*. 2013;95-B(9):1158–1164.
30. McCallum SD, Paoloni JA, Murrell GA. Five-year prospective comparison study of topical glyceryl trinitrate treatment of chronic lateral epicondylitis at the elbow. *Br J Sports Med*. 2011;45(5):416–420.
31. Jones M, Kishore M, Redfern D. Propionibacterium acnes infection of the elbow. *J Shoulder Elbow Surg*. 2011;20(5):e22–e25.
32. Kotnis NA, Chiavaras MM, Harish S. Lateral epicondylitis and beyond: imaging of lateral elbow pain with clinical-radiologic correlation. *Skeletal Radiol*. 2012;41(4):369–386.
33. Kleopa KA. In the clinic. Carpal tunnel syndrome. *Ann Intern Med*. 2015;163(5):ITC1–1.
34. Kenney RJ, Hammert WC. Physical examination of the hand. *J Hand Surg Am*. 2014;39(11):2324–2334; quiz 2334.
35. Sauvé PS, Rhee PC, Shin AY, et al. Examination of the wrist: radial-sided wrist pain. *J Hand Surg Am*. 2014;39(10):2089–2092.

36. McGee S. Chapter 62: Disorders of the nerve roots, plexuses. In: *Evidence-based Physical Diagnosis*. 3rd ed. St. Louis, MO: Saunders; 2012.
37. D'Arcy CA, McGee S. Does this patient have carpal tunnel syndrome? The rational clinical examination. *JAMA*. 2000;283(23):3110–3117.
38. Raychaudhuri SP, Deodhar A. The classification and diagnostic criteria of ankylosing spondylitis. *J Autoimmun*. 2014;48–49:128–133.
39. Al Nezari NH, Schneiders AG, Hendrick PA. Neurological examination of the peripheral nervous system to diagnose lumbar spinal disc herniation with suspected radiculopathy: a systematic review and meta-analysis. *Spine J*. 2013;13(6):657–674.
40. Scaia V, Baxter D, Cook C. The pain provocation-based straight leg raise test for diagnosis of lumbar disc herniation, lumbar radiculopathy, and/or sciatica: a systematic review of clinical utility. *J Back Musculoskelet Rehabil*. 2012;25(4):215–223.
41. Iversen T, Solberg TK, Romner B, et al. Accuracy of physical examination for chronic lumbar radiculopathy. *BMC Musculoskelet Disord*. 2013;14:206.
42. Thoomes EJ, van Geest S, van der Windt DA, et al. Value of physical tests in diagnosing cervical radiculopathy: a systematic review. *Spine J*. 2018;18(1):179–189.
43. Frank RM, Slabaugh MA, Grumet RC, et al. Hip pain in active patients: what you may be missing. *J Fam Pract*. 2012;61(12):736–744.
44. Suarez JC, Ely EE, Mutnal AB, et al. Comprehensive approach to the evaluation of groin pain. *J Am Acad Orthop Surg*. 2013;21(9):558–570.
45. Karrasch C, Lynch S. Practical approach to hip pain. *Med Clin N Am*. 2014;98(4):737–754.
46. Reiman MP, Goode AP, Hegedus EJ, et al. Diagnostic accuracy of clinical tests of the hip: a systematic review with meta-analysis. *Br J Sports Med*. 2012;47(14):893–902.
47. Prather H, Harris-Hayes M, Hunt DM, et al. Reliability and agreement of hip range of motion and provocative physical examination tests in asymptomatic volunteers. *PM R*. 2010;2(10):888–895.
48. McGee S. Chapter 57: Examination of the musculoskeletal system—the knee. In: *Evidence-based Physical Diagnosis*. 4th ed. St. Louis, MO: Saunders; 2018.
49. Smith BE, Thacker D, Crewesmith A, et al. Special tests for assessing meniscal tears within the knee: a systematic review and meta-analysis. *Evid Based Med*. 2015;20(3):88–97.
50. Morelli V, Braxton TM Jr. Meniscal, plica, patellar, and patellofemoral injuries of the knee: updates, controversies and advancements. *Prim Care*. 2013;40(2):357–382.
51. Schiphof D, van Middelkoop M, de Klerk BM, et al. Crepitus is a first indication of patellofemoral osteoarthritis (and not of tibiofemoral osteoarthritis). *Osteoarthritis Cartilage*. 2014;22(5):631–638.
52. Lester JD, Watson JN, Hutchinson MR. Physical examination of the patellofemoral joint. *Clin Sports Med*. 2014;33(3):403–412.
53. Knutson T, Bothwell J, Durbin R. Evaluation and management of traumatic knee injuries in the emergency department. *Emerg Clin North Am*. 2015;33(2):345–362.
54. Karrasch C, Gallo RA. The acutely injured knee. *Med Clin North Am*. 2014;98(4):719–736, xi.
55. Young C. In the clinic. Plantar fasciitis. *Ann Intern Med*. 2012;156(1 Pt 1):ITC1-15.
56. Papaliodis DN, Vanushkina MA, Richardson NG, et al. The foot and ankle examination. *Med Clin North Am*. 2014;98(2):181–204.

57. Tiemstra JD. Update on acute ankle sprains. *Am Fam Phys*. 2012;85(12):1170–1176.
58. Clauw DJ. Fibromyalgia: a clinical review. *JAMA*. 2014;311(15):1547–1555.
59. U.S. Department of Health and Human Services. Office of Disease Prevention and Health Promotion. Healthy People 2020. Arthritis, Osteoporosis, and Chronic Back Conditions. Available at <http://www.healthypeople.gov/2020/topics-objectives/topic/Arthritis-Osteoporosis-and-Chronic-Back-Conditions>. Accessed November 25, 2018.
60. Rui P, Okeyode T. National Ambulatory Medical Care Survey: 2015 State and National Summary Tables. 2015. Available at http://www.cdc.gov/nchs/ahcd/ahcd_products.htm. Accessed November 25, 2018.
61. Davis MA, Onega T, Weeks WB, et al. Where the United States spends its spine dollars: expenditures on different ambulatory services for the management of back and neck conditions. *Spine (Phila Pa 1976)*. 2012;37(19):1693–1701.
62. Qaseem A, Wilt TJ, McLean RM, et al; Clinical Guidelines Committee of the American College of Physicians. Noninvasive treatments for acute, subacute, and chronic low back pain: a clinical practice guideline from the American College of Physicians. *Ann Intern Med*. 2017;166(7):514–530.
63. Chou R, Shekelle P. Will this patient develop persistent disabling low back pain? *JAMA*. 2010;303(13):1295–1302.
64. Chou R, Deyo R, Friedly J, et al. Systemic pharmacologic therapies for low back pain: a systematic review for an American College of Physicians Clinical Practice Guideline. *Ann Intern Med*. 2017;166(7):480–492.
65. U.S. Preventive Services Task Force; Curry SJ, Krist AH, et al. Screening for osteoporosis to prevent fractures: U.S. Preventive Services Task Force recommendation statement. *JAMA*. 2018;319(24):2521–2531.
66. Ensrud KE, Crandall CJ. Osteoporosis. *Ann Intern Med*. 2017;167(3):ITC17–ITC32.
67. U.S. Preventive Services Task Force. Screening for osteoporosis: U.S. Preventive Services Task Force recommendation statement. *Ann Intern Med*. 2011;154(5):356–364.
68. Cosman F, de Beur SJ, LeBoff MS, et al. Clinician’s guide to prevention and treatment of osteoporosis. *Osteoporos Int*. 2014;25(10):2359–2381.
69. Nguyen ND, Ahlborg HG, Center JR, et al. Residual lifetime risk of fractures in women and men. *J Bone Miner Res*. 2007;22(6):781–788.
70. Wright NC, Looker AC, Saag KG, et al. The recent prevalence of osteoporosis and low bone mass in the United States based on bone mineral density at the femoral neck or lumbar spine. *J Bone Miner Res*. 2014;29(11):2520–2526.
71. Office of Dietary Supplements, National Institutes of Health. Calcium. Dietary Supplement Fact Sheet. 2018. Available at <http://ods.od.nih.gov/factsheets/Calcium-HealthProfessional/>. Accessed June 6, 2015.
72. Office of Dietary Supplements, National Institutes of Health. Vitamin D. Fact Sheet for Health Professionals. 2018. Available at <http://ods.od.nih.gov/factsheets/VitaminD-HealthProfessional/>. Accessed June 6, 2015.
73. Ross AC, Manson JE, Abrams SA, et al. The 2011 report on dietary reference intakes for calcium and vitamin D from the Institute of Medicine: what clinicians need to know. *J Clin Endocrinol Metab*. 2011;96(1):53–58.

74. LeFevre ML; U.S. Preventive Services Task Force. Screening for vitamin D deficiency in adults: U.S. Preventive Services Task Force recommendation statement. *Ann Intern Med*. 2015;162(2):133–140.
75. Qaseem A, Forcica MA, McLean RM, et al; Clinical Guidelines Committee of the American College of Physicians. Treatment of low bone density or osteoporosis to prevent fractures in men and women: a clinical practice guideline update from the American College of Physicians. *Ann Intern Med*. 2017;166(11):818–839.
76. Bergen G, Stevens MR, Burns ER. Falls and fall injuries among adults aged ≥ 65 years—United States, 2014. *MMWR Morb Mortal Wkly Rep*. 2016;65(37):993–998.
77. Centers for Disease Control and Prevention. Costs of falls among older adults. 2016. Available at <https://www.cdc.gov/homeandrecreationalsafety/falls/fallcost.html>. Accessed November 26, 2018.
78. Grossman DC, Curry SJ, et al. Interventions to prevent falls in community-dwelling older adults: U.S. Preventive Services Task Force recommendation statement. *JAMA*. 2018;319(16):1696–1704.
79. Stevens JA, Phelan EA. Development of STEADI: a fall prevention resource for health care providers. *Health Promot Pract*. 2013;14(5):706–714.
80. Centers for Disease Control and Prevention. About CDC’s STEADI (Stopping Elderly Accidents, Deaths, & Injuries) Tool Kit. Updated July 1, 2015. Available at <http://www.cdc.gov/steadi/about.html>. Accessed November 26, 2018.
81. Rubenstein LZ, Vivrette R, Harker JO, et al. Validating an evidence-based, self-rated fall risk questionnaire (FRQ) for older adults. *J Safety Res*. 2011;42(6):493–499.
82. Neogi T. Gout. *New Engl J Med*. 2011;364(5):443–452.
83. Davatchi F. Behçet’s disease. *Int J Rheum Dis*. 2014;17(4):355–357.
84. Hatemi G, Yazici H, Yazici H. Behçet’s syndrome. *Rheum Dis Clin North Am*. 2013;39(2):245–261.
85. Balague F, Mannion AF, Pellise F, et al. Non-specific low back pain. *Lancet*. 2012;379(9814):482–491.
86. Golub AL, Laya MB. Osteoporosis: screening, prevention, and management. *Med Clin North Am*. 2015;99(3):587–606.
87. Kreiner DS, Shaffer WO, Baisden JL, et al. An evidence-based clinical guideline for the diagnosis and treatment of degenerative lumbar spinal stenosis (update). *Spine J*. 2013;13(7):734–743.
88. Suri P, Rainville J, Kalichman L, et al. Does this older adult with lower extremity pain have the clinical syndrome of lumbar spinal stenosis? *JAMA*. 2010;304(23):2628–2636.
89. Assassi S, Weisman MH, Lee M, et al. New population-based reference values for spinal mobility measures based on the 2009–2010 National Health and Nutrition Examination Survey. *Arthritis Rheumatol*. 2014;66(9):2628–2637.

CHAPTER 24

Nervous System

The Bates' suite offers these additional resources to enhance learning and facilitate understanding of this chapter:

- *Bates' Pocket Guide to Physical Examination and History Taking*, 9th edition
- *Bates' Visual Guide to Physical Examination* (Vols. 17 and 18: Nervous System)
- thePoint online resources, for students and instructors:
<http://thepoint.lww.com>

ANATOMY AND PHYSIOLOGY

Accurate localization of lesions within the nervous system requires knowledge of its anatomy and organization. Begin by reviewing [Figure 24-1](#).

The nervous system can be divided into the central nervous system (CNS) and the peripheral nervous system (PNS). The *central nervous system* comprises the brain and the spinal cord. The *peripheral nervous system* includes the spinal nerves exiting the spinal cord, the peripheral nerves, and muscles.

Central Nervous System

Brain.

The brain is a vast network of nerve cells, called *neurons*, interconnected through *axons*—single long fibers that conduct impulses from one neuron to another ([Fig. 24-2](#)). The largest part of the brain is called the *cerebrum* and is divided into two halves called *cerebral hemispheres*. Each cerebral

hemisphere is subdivided into *frontal*, *parietal*, *temporal*, and *occipital lobes*.

Peripheral nervous system:

Central nervous system:

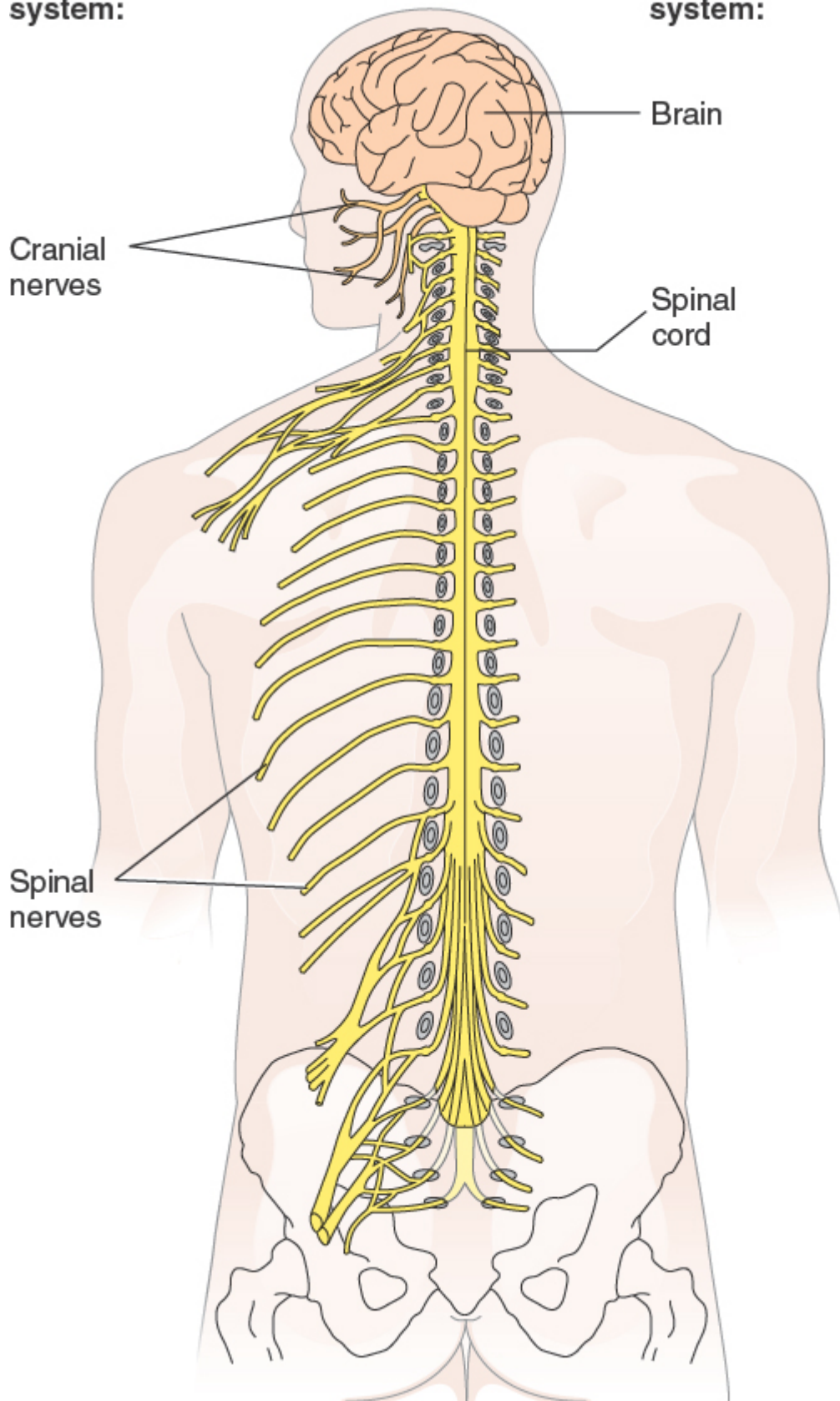

FIGURE 24-1. Central nervous system (CNS) and peripheral nervous system (PNS), coronal section. (Modified from Cohen BJ, Hull KL. *Memmler's The Human Body in Health and Disease*. 14th ed. Jones & Bartlett Learning; 2019, [Fig. 9-1.](#))

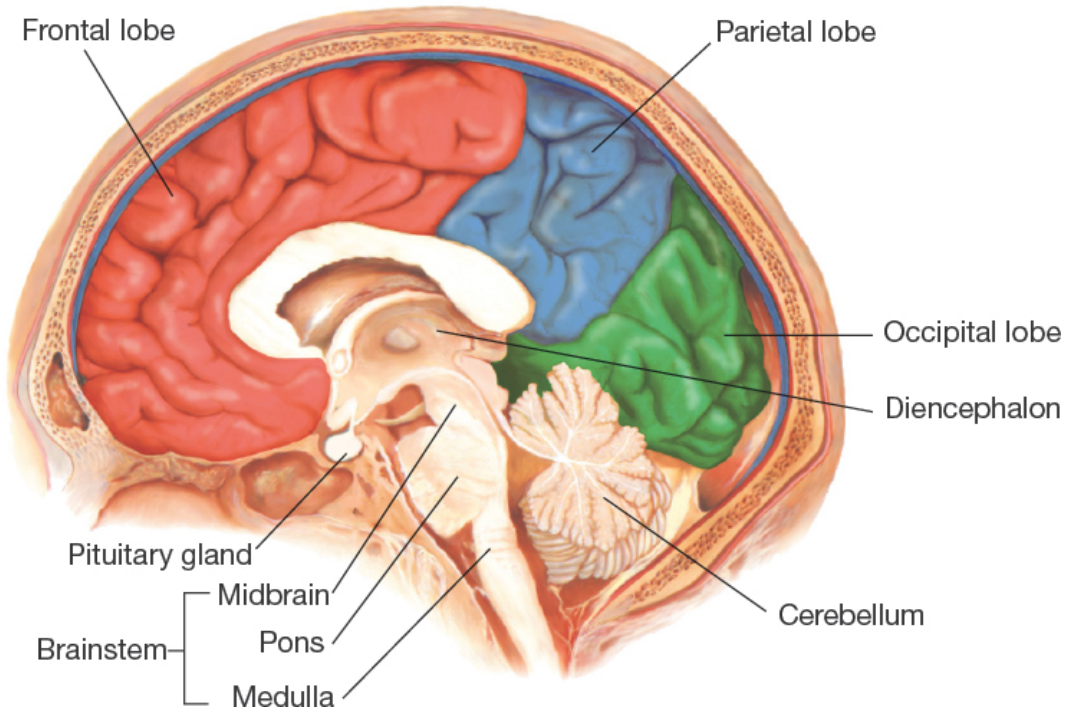

FIGURE 24-2. Right half of the brain, medial view.

Brain tissue may be gray or white. *Gray matter* consists of aggregations of neuronal cell bodies. It rims the surfaces of the cerebral hemispheres, forming the *cerebral cortex*. *White matter* consists of neuronal axons that are coated with myelin. The *myelin sheaths*, which create the white color, allow nerve impulses to travel more rapidly.

Each region of the cerebral cortex has a specialized function ([Fig. 24-3](#)). Comprehension of speech, for example, is controlled by a portion of the posterior, superior temporal lobe in the dominant (usually left) hemisphere.

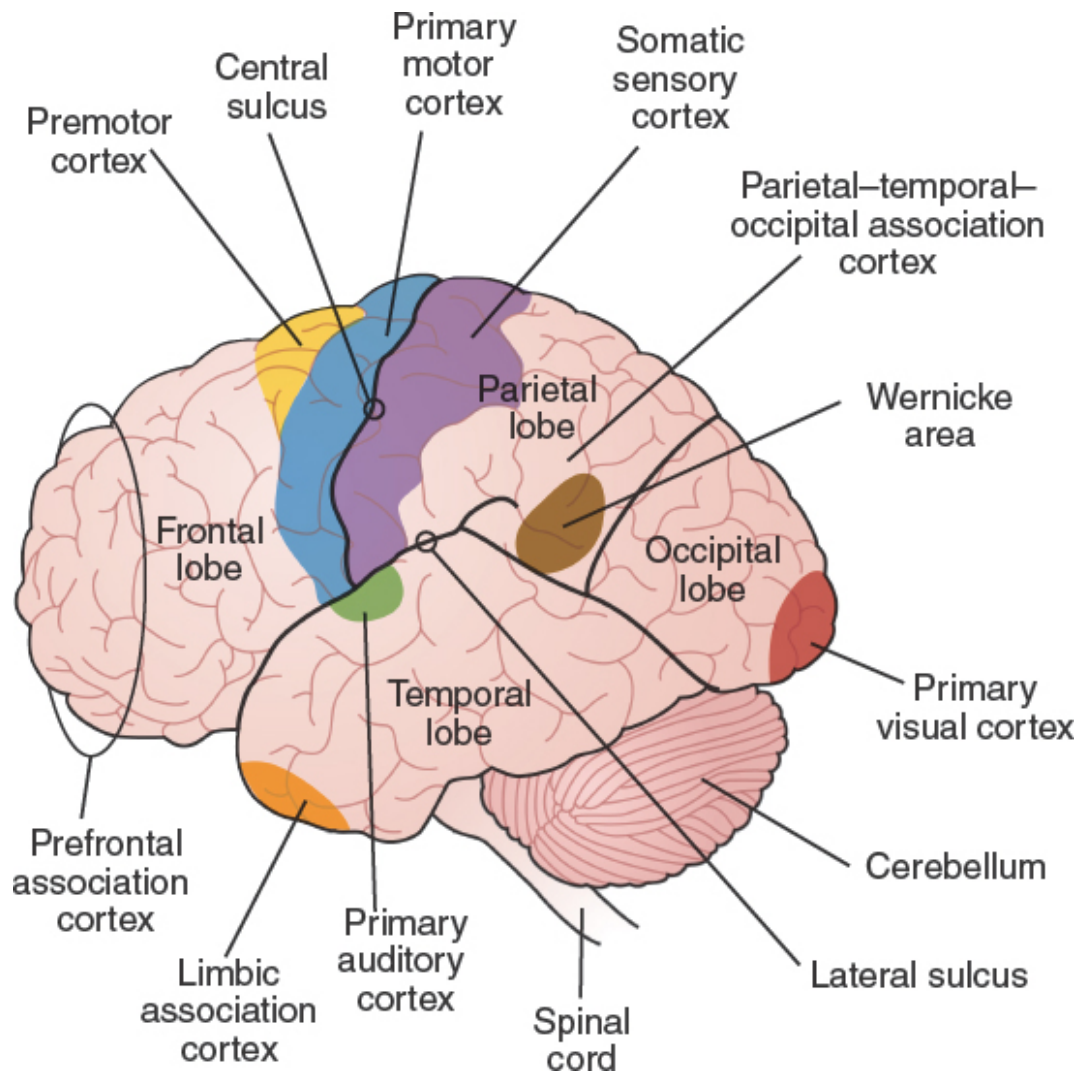

FIGURE 24-3. Regions of the cerebral cortex and selected functions. (From Rhoades RA, Bell DR. *Medical Physiology: Principles for Clinical Medicine*. 5th ed. Wolters Kluwer; 2018, Fig. 7-12.)

Deep in the brain lie additional clusters of gray matter. These include the *basal ganglia*, which affect movement, and the inferior surface of the frontal lobes (*diencephalon*), which includes the thalamus and the hypothalamus. The *thalamus* processes sensory impulses and relays them to the cerebral cortex. The *hypothalamus* maintains homeostasis and regulates temperature, heart rate, and blood pressure. It also affects the endocrine system and governs emotional behaviors such as anger and sexual drive. Hormones secreted in the hypothalamus act directly on the pituitary gland. The *internal capsule* is a white-matter structure where myelinated fibers converge from

the cerebral cortex and descend into the brainstem. The major descending motor pathway, the *corticospinal tract*, runs through the internal capsule.

The *brainstem* connects the upper part of the brain with the spinal cord and has three sections: the *midbrain*, the *pons*, and the *medulla* (see Fig. 24-2). Consciousness relies on the interaction between intact cerebral hemispheres and a structure in the inferior surface of the frontal lobes (*diencephalon*) and upper brainstem, the *reticular activating (arousal) system*. The *cerebellum*, which lies at the base of the brain, coordinates all movement and helps maintain the body upright in space (see Fig. 24-3).

Spinal Cord.

The lower brainstem (*medulla*) connects directly to the *spinal cord*. Like the brain, the spinal cord contains both gray matter and white matter. The gray matter consists of aggregations of neuronal cell bodies; note the butterfly appearance of the gray matter nuclei and their *anterior* and *posterior horns* (Fig. 24-4). The outer portions are made up of white matter tracts relaying signals between the brain and PNS.

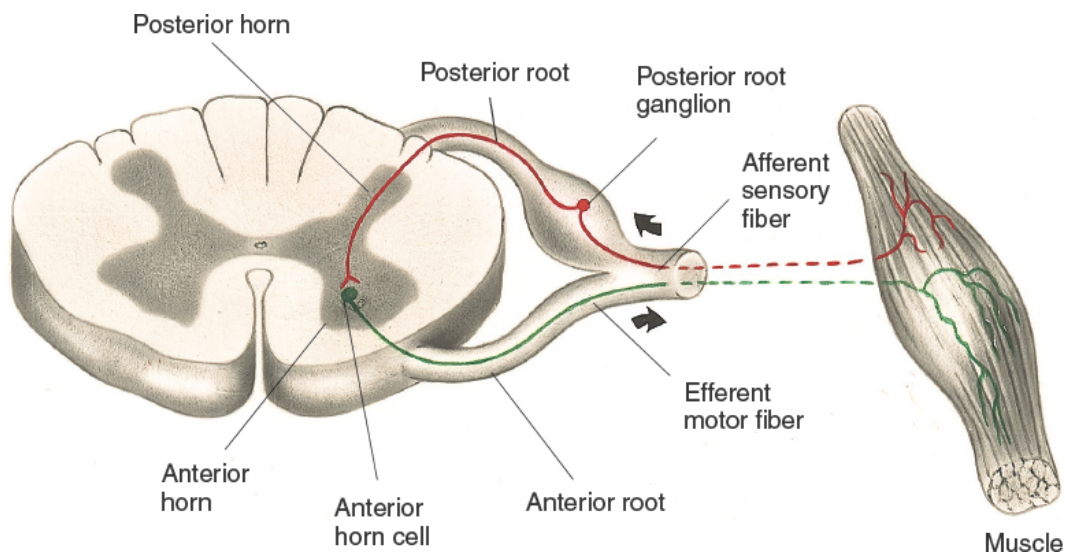

FIGURE 24-4. Spinal cord, cross section and the spinal reflex arc.

As shown in Figure 24-5, the *spinal cord* is encased within the bony *vertebral column* and terminates at the first or second lumbar vertebra (L1, L2). The cord provides a series of segmental relays with the periphery, serving as a conduit for information flow to and from the brain. Motor

signals exit the cord through *anterior nerve roots* and sensory signals are relayed in via *posterior nerve roots*. The nerve roots join to form *spinal nerves* which in turn form *peripheral nerves*.



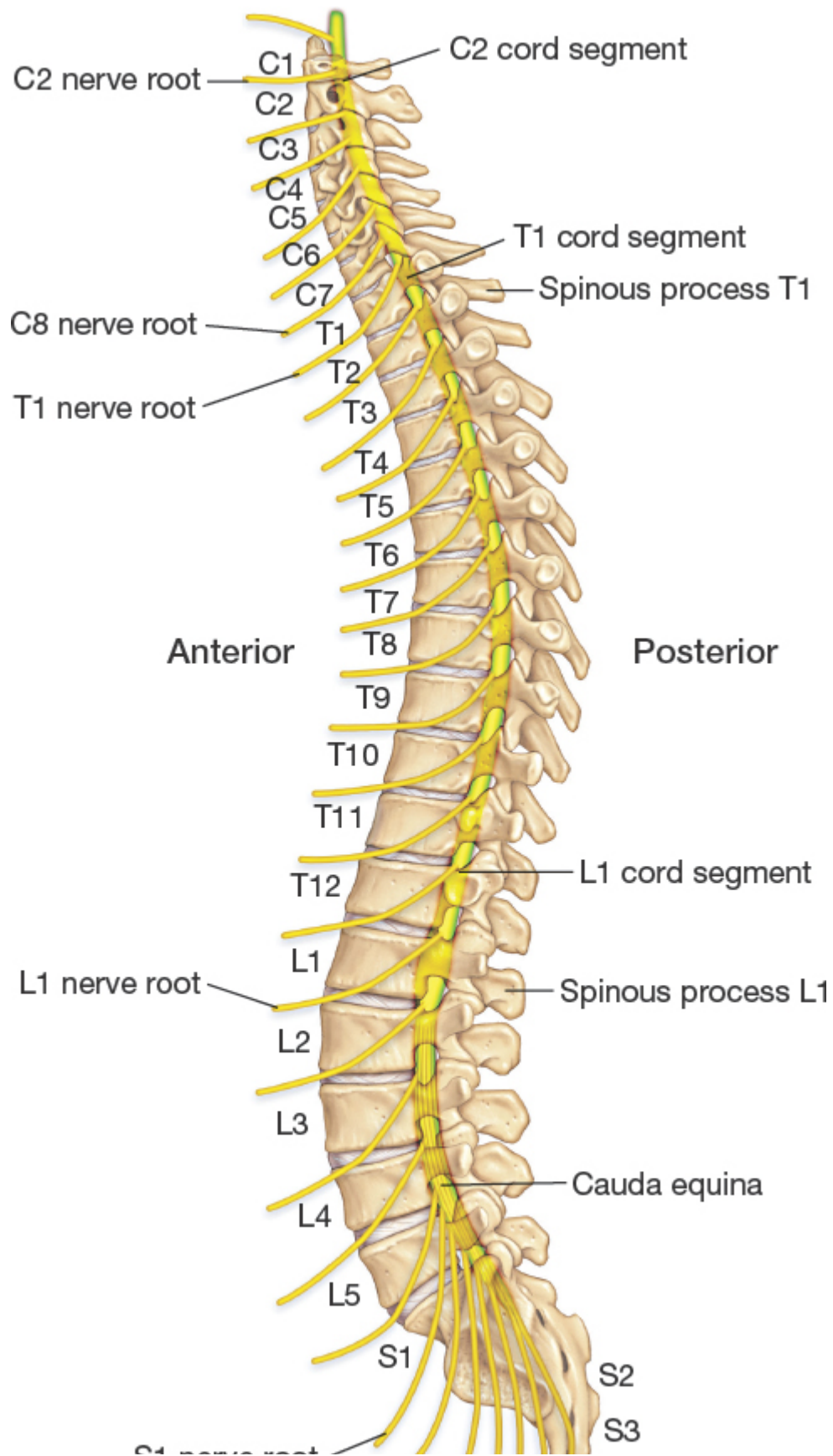

FIGURE 24-5. Spinal cord, lateral view.

The spinal cord is divided into segments related to pairs of exiting spinal nerves: *cervical*, from C1 to C8; *thoracic*, from T1 to T12; *lumbar*, from L1 to L5; *sacral*, from S1 to S5; and *coccygeal*. The spinal cord is thickest in the cervical segment, which contains nerve tracts to and from both the upper and lower extremities. Note that the spinal cord is not as long as the vertebral canal. The lumbar and sacral roots travel the longest intraspinal distance and fan out like a horse's tail after the spinal cord ends at L1–L2, giving rise to the term *cauda equina*.

To avoid injury to the spinal cord, most lumbar punctures are performed at the L3–L4 or L4–L5 vertebral interspaces.^{1,2}

Peripheral Nervous System

The *peripheral nervous system* (PNS) includes the *cranial nerves* (CNs) and *peripheral nerves* that project to the heart, visceral organs, skin, and limbs. Both the somatic nervous system and the autonomic nervous system rely on the PNS. The *somatic nervous system* regulates muscle movements and response to the sensations of touch and pain; the *autonomic nervous system* connects to internal organs to control automatic functions like digestion and maintenance of blood pressure. The autonomic nervous system consists of both the *sympathetic nervous system*, which mobilizes organs and their functions during times of stress and arousal, and the *parasympathetic nervous system*, which conserves energy and resources during times of rest and relaxation.³

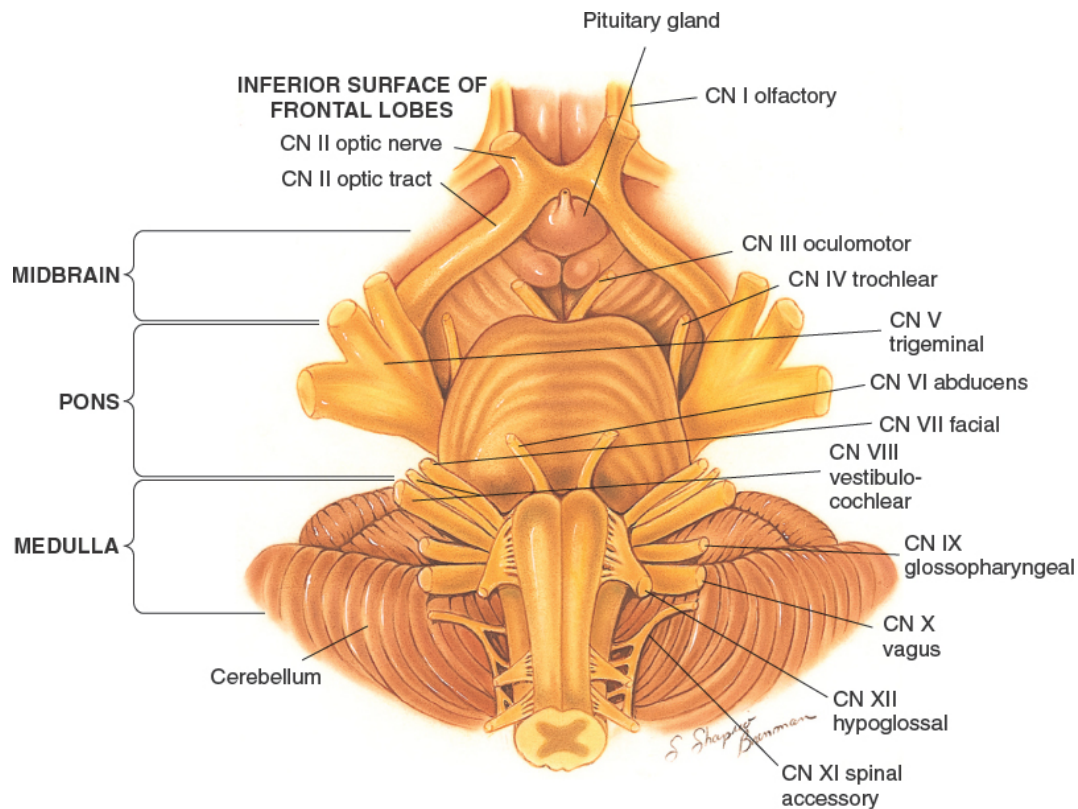

FIGURE 24-6. Cranial nerves, inferior surface of the brain.

Cranial Nerves.

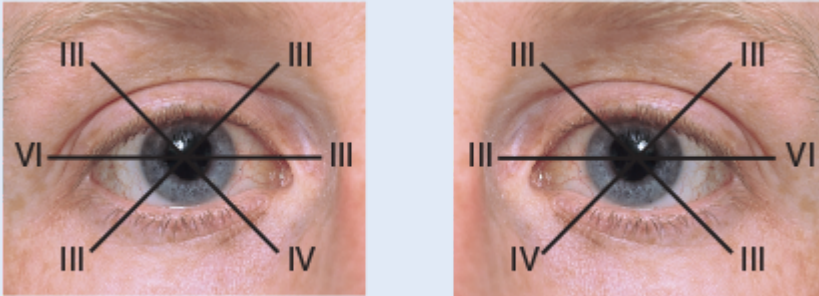
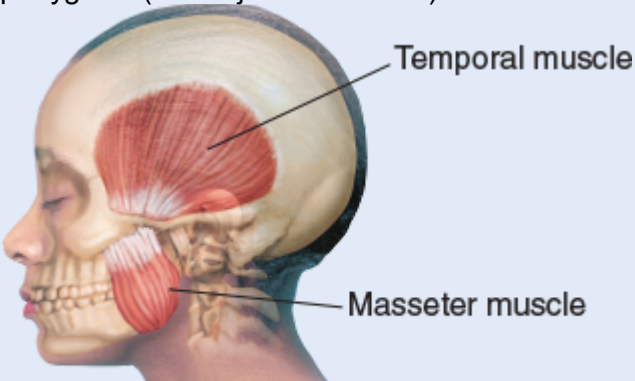
The 12 pairs of *cranial nerves (CNs)* emerge from the cranial vault through skull foramina and canals to structures in the head and neck. They are numbered sequentially with Roman numerals in rostral to caudal order as they arise from the brain and brainstem ([Box 24-1](#)). CNs III through XII arise from the brainstem analogous to other peripheral nerves, as illustrated in [Figure 24-6](#). CNs I and II are actually white matter tracts emerging as direct extensions from the brain. Some CNs are limited to general motor and/or sensory functions, whereas others are specialized, serving smell (I), vision (II), or hearing (VIII).

Peripheral Nerves.

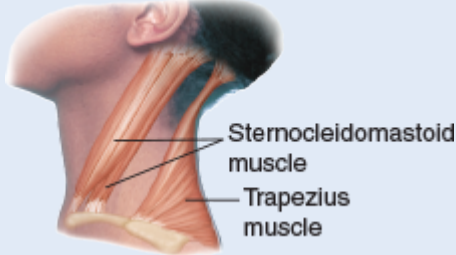
Spinal and peripheral nerves carry impulses to and from the spinal cord. A total of 31 pairs of spinal nerves attach to the spinal cord: 8 *cervical*, 12 *thoracic*, 5 *lumbar*, 5 *sacral*, and 1 *coccygeal*. Each nerve has an *anterior (ventral) root* containing motor fibers, and a *posterior (dorsal) root* containing sensory fibers. The anterior and posterior roots merge to form a

short *spinal nerve*, <5 mm long. Spinal nerve fibers commingle with each other in plexuses outside the cord, from which peripheral nerves emerge. Most peripheral nerves contain both sensory (*afferent*) and motor (*efferent*) fibers.

Box 24-1. Cranial Nerves

No.	Name	Function
I	Olfactory	Sense of smell
II	Optic	Vision
III	Oculomotor	Pupillary constriction, opening the eye (lid elevation), and most extraocular movements
 <div style="display: flex; justify-content: space-around; margin-top: 5px;"> Right Left </div>		
IV	Trochlear	Downward, internal rotation of the eye
V	Trigeminal	<i>Motor</i> —temporal and masseter muscles (jaw clenching), lateral pterygoids (lateral jaw movement)
 <p style="text-align: center;">C2 = cervical spine 2. C2 = cervical spine 2.</p>		
<i>Sensory</i> —facial. The nerve has three divisions: (1) ophthalmic, (2) maxillary, and (3) mandibular.		



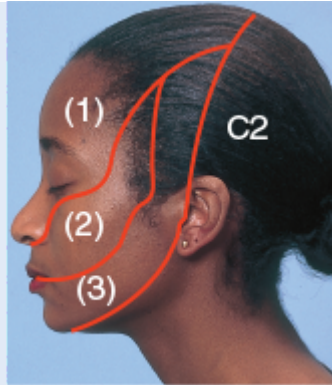

VI	Abducens	Lateral deviation of the eye
VII	Facial	<i>Motor</i> —facial movements, including those of facial expression, closing the eye, and closing the mouth <i>Sensory</i> —taste for salty, sweet, sour, and bitter substances on the anterior two-thirds of the tongue and sensation from the ear
VIII	Vestibulocochlear	Hearing (cochlear division) and balance (vestibular division)
IX	Glossopharyngeal	<i>Motor</i> —pharynx <i>Sensory</i> —posterior portions of the eardrum and ear canal, the pharynx, and the posterior tongue, including taste (salty, sweet, sour, bitter)
X	Vagus	<i>Motor</i> —palate, pharynx, and larynx <i>Sensory</i> —pharynx and larynx
XI	Spinal accessory	<i>Motor</i> —the sternocleidomastoid and trapezius 
XII	Hypoglossal	<i>Motor</i> —tongue

Motor Pathways

The primary motor system controlling voluntary movement is called the *corticospinal* or *pyramidal* system. It is best thought of as a two-part system, consisting of *upper motor neurons* and *lower motor neurons*. The cell bodies of upper motor neurons lie in the motor strip of the cerebral cortex (see Fig. 24-7). Their axons project to lower motor neurons through a white matter bundle called the *corticospinal tract*. Motor fibers travel to the

brainstem through the internal capsule deep in the brain. In the lower medulla, the corticospinal tracts form an anatomical structure resembling a pyramid—hence the alternative name, the *pyramidal tracts*. At the junction of the medulla and the cervical spinal cord, most of these fibers *decussate*, or cross to the opposite side of the medulla. Because of this crossing, the right side of the brain controls movement on the left side of the body, and vice/versa.

After crossing, corticospinal tract fibers continue downward through the spinal cord to synapse with lower motor neurons. The cell bodies of lower motor neurons reside in the anterior horns of the spinal cord, so they are also called *anterior horn cells*. Some lower motor neurons controlling the motor function of cranial nerves reside in the brainstem, however. The *corticobulbar tract* refers to those upper motor neuron axons that project to these lower motor neurons. Axons from lower motor neurons transmit impulses either through cranial nerves, or through the anterior roots of the spinal cord and spinal nerves into peripheral nerves. These impulses terminate at the *neuromuscular junction*, which mediates muscle contraction.

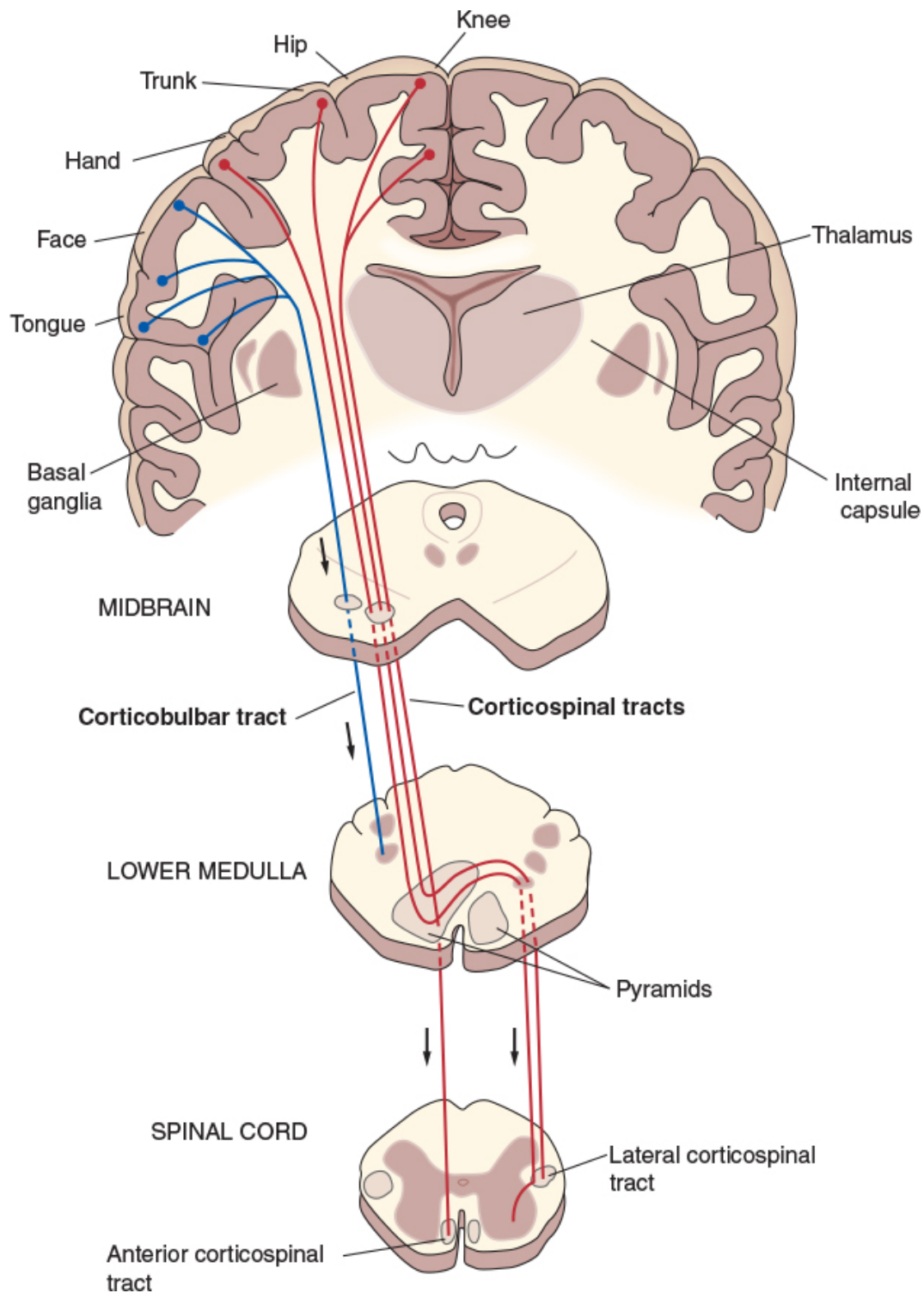

FIGURE 24-7. Motor pathways: corticospinal and corticobulbar tracts.

Box 24-2 describes three systems that control motor function. The corticospinal tracts have an inhibitory effect on lower motor neurons; upper

motor neuron or corticospinal tract damage leads to *increased muscle tone* and *hyperreflexia* because the lower motor neurons are disinhibited. By contrast, lower motor neuron damage causes *decreased muscle tone* and *hyporeflexia*; *atrophy* and *fasciculations* can also be seen. Characteristic upper motor neuron signs (increased muscle tone, hyperreflexia) and lower motor neuron signs (decreased muscle tone, hyporeflexia, fasciculations and atrophy) can be demonstrated on neurologic examination to help distinguish between the two possibilities.

Box 24-2. Control of Motor Function

- **Corticospinal (pyramidal) tract.** The corticospinal tracts mediate voluntary movement and integrate skilled, complicated, or delicate movements by stimulating selected muscular actions and inhibiting others. They synapse on lower motor neurons in the spinal cord which directly mediate movement. Damage to the corticospinal tract system causes *weakness*.
- **Basal ganglia system.** This complex system helps to maintain normal muscle tone and to control body movements, especially gross automatic movements such as walking. Damage to the basal ganglia can cause *rigidity*, *slowness of movement (bradykinesia)*, *involuntary movements*, and/or *disturbances in posture and gait*.
- **Cerebellar system.** The cerebellum receives both sensory and motor input and coordinates motor activity, maintains equilibrium, and helps to control posture. Damage to the cerebellar system can *impair coordination* (called **ataxia**), *gait*, *equilibrium*, and *decrease muscle tone*. The cerebellum also helps coordinate eye movements and speech, so other signs like *nystagmus* or *dysarthria* may be seen.

Weakness can be caused by damage to upper motor neurons or their projections (the corticospinal tract) or by damage to lower motor neurons or their projections (the cranial nerves, spinal nerve roots, or peripheral nerves).

Higher motor pathways depend on intact lower motor neurons to affect movement. Damage to lower motor neurons leads to paralysis or weakness of the affected segment(s) even if the higher motor pathways are intact. When the corticospinal tract is damaged or destroyed, its functions are reduced or lost below the level of injury. The affected limb becomes weak or paralyzed, and skilled, complicated, or delicate movements are performed poorly when compared with gross movements.

When upper motor neuron systems are damaged above their crossover in the medulla, motor impairment develops on the *opposite or contralateral* side. In damage below the crossover, motor impairment occurs on the *same or ipsilateral* side of the body.

Two other systems do not control movement directly but help modulate the effects of the corticospinal tract system. The *basal ganglia* are collections of gray matter deep within the cerebral hemispheres. Their activity helps facilitate desired voluntary movement and inhibit unwanted movements. The *cerebellum* at the base of the brain helps coordinate movement and control posture by integrating visual, proprioceptive, and vestibular sensory inputs together with the desired motor plan.

Disease of the basal ganglia system or cerebellar system does not cause paralysis but can be disabling.

Sensory Pathways

Sensory impulses give rise to conscious sensation, locate body position in space, and help regulate internal autonomic functions such as blood pressure, heart rate, and respiration.

A complex system of sensory receptors relays impulses from skin, mucous membranes, muscles, tendons, and viscera that travel through peripheral projections into the dorsal (posterior) root ganglia, where a second projection of the ganglia directs impulses centrally into the spinal cord (Fig. 24-8). Sensory impulses then travel to the sensory cortex of the brain via one of two pathways: the *spinothalamic tract*, consisting of smaller sensory neurons with unmyelinated or thinly myelinated axons, and the *posterior columns*, which have larger neurons with heavily myelinated axons.⁴

The peripheral component of the small-fiber *spinothalamic tract* arises in free nerve endings in the skin that register pain, temperature, and crude touch. Within one or two spinal segments from their entry into the cord, these fibers pass into the posterior horn and synapse with second-order neurons. The

axons of these second-order neurons then cross to the opposite side and pass upward into the thalamus.

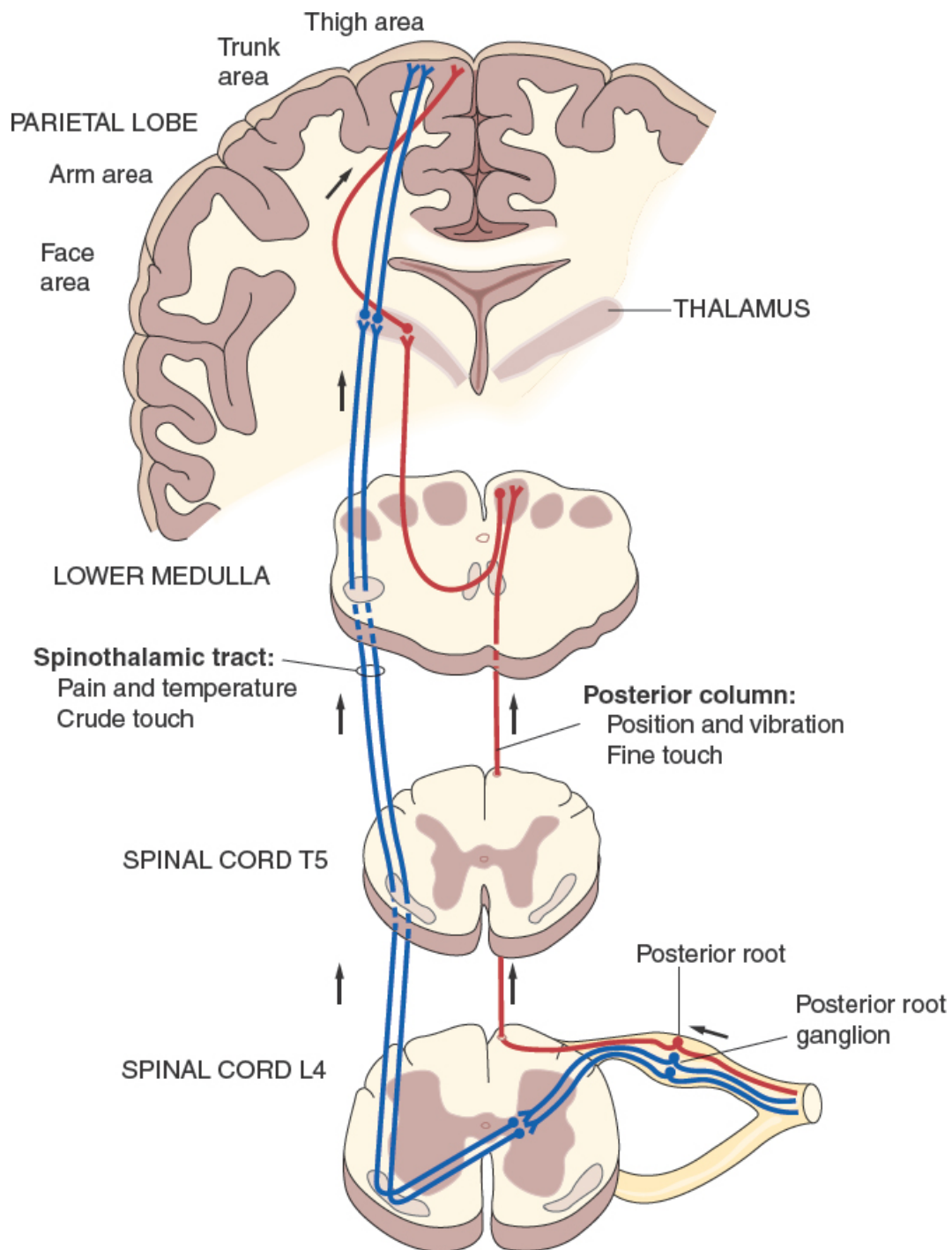

FIGURE 24-8. Sensory pathways: spinothalamic tract and posterior columns.

In the *posterior column system*, the peripheral large-fiber projections of the *dorsal root ganglia* transmit the sensations of vibration, proprioception, kinesthesia, pressure, and fine touch from skin and joint position receptors to the dorsal root ganglia. Central projections travel upwards in the posterior columns to second-order sensory neurons in the medulla on the same side of the body. Axons projecting from these second-order neurons cross to the opposite side at the medullary level and continue on to the thalamus.

Patients with diabetes with small-fiber neuropathy report sharp, burning, or shooting foot pain, whereas those with large-fiber neuropathy experience numbness and tingling or even no sensation at all.^{5,6}

At the thalamic level, the general quality of sensation is perceived (e.g., pain, cold, pleasant, unpleasant), but not fine distinctions. For full perception, a third group of sensory neurons sends impulses from the thalamus to the sensory cortex of the brain. Here, stimuli are localized, and higher-order discriminations are made.

See Table 24-1, Disorders of the Central and Peripheral Nervous Systems, pp. 907–909.

Dermatomes.

A *dermatome* is the band of skin innervated by the sensory root of a single spinal nerve. Knowledge and testing of dermatomes are valuable when localizing a lesion to a specific spinal cord segment. See the dermatome maps on pp. 884–885.

Lesions at different points in the sensory pathways produce different kinds of sensory loss. A lesion in the sensory cortex may not impair the perception of pain, touch, and position, for example, but does impair finer discrimination. A patient with this lesion cannot appreciate the size, shape, or texture of an object by feeling it and therefore cannot identify it. Loss of position and vibration sense, with preservation of other sensations, points to disease of the posterior columns. Loss of all sensations from the waist down, together with paralysis and hyperactive reflexes in the legs, indicates severe transverse damage to the spinal cord.

Crude and light touch are often preserved despite partial damage to the cord because impulses originating on one side of the body travel up both sides of the cord.

Spinal Reflexes: Muscle Stretch Response

The *muscle stretch reflexes* are relayed over structures of both the CNS and PNS. Since the tendons are not the primary structures involved, the term muscle stretch reflexes is more precise than the commonly used *deep tendon reflexes*. A *reflex* is an involuntary stereotypical response that may involve as few as two neurons, one afferent (sensory) and one efferent (motor), across a single synapse. The muscle stretch reflexes in the arms and legs are such *monosynaptic reflexes*. They illustrate the simplest unit of sensory and motor function. Other reflexes are *polysynaptic*, involving interneurons interposed between sensory and motor neurons.

For the reflex to occur, all components of the reflex arc must be intact: sensory nerve fibers, spinal cord synapse, motor nerve fibers, neuromuscular junction, and muscle fibers. Tapping the tendon activates special sensory fibers in the partially stretched muscle, triggering a sensory impulse that travels to the spinal cord via a peripheral nerve. The stimulated sensory fiber synapses directly with the anterior horn cell innervating the same muscle. When the impulse crosses the neuromuscular junction, the muscle suddenly contracts, completing the reflex arc.

Because each muscle stretch reflex involves specific spinal segments, together with their sensory and motor fibers, an abnormal reflex helps you locate a pathologic lesion. Learn the segmental levels of the muscle stretch reflexes, which are listed in [Box 24-3](#) in descending order from C6–C7 through S1.

Box 24-3. Muscle Stretch Reflexes

Triceps reflex	Cervical 6, 7
Brachioradialis (supinator) reflex	Cervical 5, 6
Biceps reflex	Cervical 5, 6
Knee reflex	Lumbar 2, 3, 4
Ankle reflex	Sacral 1

HEALTH HISTORY: GENERAL APPROACH

For many of the body systems, the history provides the essential clues to diagnosis. While this is true for the nervous system, the neurologic examination allows you to assess all levels of nervous system function to a unique degree. With practice, you can obtain a history and perform a thorough yet efficient neurologic examination that enables you to detect the wide breadth of neurologic illness.

When neurologic disease is suspected, two complimentary questions should guide your assessment: (1) What is the localization of the responsible lesion (or lesions) in the nervous system? (2) What is the underlying pathophysiology that explains the patient's symptoms and neurologic findings?

These questions are not answered separately, but iteratively as you learn about the patient from the patient's spontaneous responses during the interview. It is important to consider both of these questions because different pathophysiologic processes may affect the same structures and produce similar symptoms. Reaching a neurologic diagnosis through this process is considered difficult by many and requires practice.

Assessment of the nervous system begins with the first moments of the patient encounter and continues throughout the interview. If you suspect that the patient's mental status is abnormal, you may need to proceed directly to formal mental status testing, described in [Chapter 9](#), Cognition, Behavior, and Mental Status. If there is significant impairment, for example, disorientation to person or place, the history may be unreliable, so you will need other observers to obtain critical information.

See [Chapter 9](#), Cognition, Behavior, and Mental Status, p. 245, techniques to conduct the formal mental status examination.

The *pattern of symptoms* often aids with localization. If the patient complains of weakness, for example, identify whether one side of the body is affected or both. Identify if proximal muscles, distal muscles, or both are

weak. Always ask about other neurologic symptoms even if they are not volunteered by the patient. A patient complaining of trouble walking and falls may not realize that numbness in the feet could be related, for example.

Remember that lesions at different levels of the nervous system can cause the same symptoms. For example, distal leg weakness can be caused by lesions in the brain, brainstem, spinal cord, spinal nerve root, peripheral nerve, and muscles. In addition, neurologic disease can have positive or negative effects, or both. There may be *irritative phenomena*, for example, such as a “pins-and-needles” sensation (*paresthesia*), **myoclonus**, or focal seizures with jerking of a limb on one side of the body. In contrast, some parts of the nervous system, as in the parietal lobe, are *relatively silent*—extensive lesions can even be present without causing any symptoms at all.

The time course of a patient’s symptoms can provide clues to the pathophysiology. The sudden onset of difficulty speaking, for example, may suggest a stroke whereas a progressive worsening of speech over a few months may suggest a brain tumor. Remember that symptoms may be transient, such as in a transient ischemic attack (TIA) or an attack of multiple sclerosis. Patients may be less likely to volunteer symptoms that are no longer present; specifically asking about past symptoms can help better elucidate the time course and lead to more accurate diagnosis.

Common or Concerning Symptoms

- Headache
- Dizziness or lightheadedness
- Weakness (generalized, proximal, or distal)
- Numbness or abnormal or absent sensation
- Fainting and blacking out (near-syncope and syncope)
- Seizures
- Tremors or involuntary movements

Other common symptoms that may involve the nervous system are addressed in more detail in the following sections:

- Confusion (see Chapter 9, Cognition, Behavior, and Mental Status, p. 266)
- Memory loss (see Chapter 9, Cognition, Behavior, and Mental Status, p. 249)
- Trouble speaking (see Table 24-2, Disorders of Speech, p. 910)
- Vision loss or double vision (see Chapter 12, Eyes, p. 362)
- Difficulty walking (see Table 24-3, Abnormalities of Gait and Posture, p. 911)

Headache

Headache is one of the most common symptoms in clinical practice, with a lifetime prevalence of 30% in the general population.^{7,8} Among types of headaches, tension headache predominates, affecting half of all individuals during their lifetime.⁹ Neurologic causes such as subarachnoid hemorrhage, meningitis, or mass lesions are especially ominous. Headaches are generally classified as *primary* (without an identified underlying disease) or *secondary* (with an identified underlying disease). However, every headache warrants careful evaluation for life-threatening secondary causes such as meningitis, subarachnoid hemorrhage, or mass lesion.

Primary headaches include migraine, tension, cluster, trigeminal autonomic cephalalgias and chronic daily headaches; *secondary headaches* arise from underlying structural, systemic, or infectious causes such as meningitis or subarachnoid hemorrhage and may be life threatening.^{10–12}

Obtaining a thorough history is critical because the physical examination will often be normal in patients with headache. In fact, the presence of any abnormal findings on examination raises concern for a secondary headache and should always prompt additional work-up.

See Tables 24-4 and 24-5 on Primary Headaches and Secondary Headaches and Cranial Neuralgias on pp. 912–917.

The approach to headache is similar to your approach to assessing pain elsewhere in the body—ask about the location, character, severity, onset, and time course of the headache. Is it unilateral or bilateral? Severe with sudden

onset, like a thunderclap? Steady or throbbing? Continuous or intermittent? Is there an aura? Is the headache “typical” or is there something different?

Subarachnoid hemorrhage classically presents as “the worst headache of my life” with instantaneous onset.^{13–15} Severe headache and stiff neck accompany meningitis.^{16–18} Dull headache increased by coughing and sneezing, especially when recurring in the same location, occurs in mass lesions from brain tumors or abscess.^{19,20}

An atypical presentation of the patient’s usual migraine may be suspicious for stroke, especially in women using hormonal contraceptives.^{21–24}

Migraine headache is often preceded by an aura or prodrome, and is highly likely if three of the five “POUND” features are present: **P**ulsatile or throbbing; **O**ne-day duration, or lasts 4 to 72 hours if untreated; **U**nilateral; **N**ausea or vomiting; **D**isabling or intensity causing interruption of daily activity.^{24,25}

Exacerbating or Alleviating Symptoms.

Identify any exacerbating or alleviating factors; for example, does the headache get worse with coughing, sneezing, or sudden head movements, which can alter intracranial pressure dynamics?

Presenting and Associated Symptoms.

The three most important attributes of headache are its *severity*, its *chronologic pattern*, and its *associated symptoms*. Is the headache severe and of sudden onset? Does it intensify over several hours? Is it episodic? Or is it chronic or recurring? Is there a recent change in its pattern? Does the headache recur at the same time every day? What other symptoms, especially weakness or numbness in an arm or leg?

If headache is severe and of sudden onset, consider subarachnoid hemorrhage or meningitis.²⁶

Migraine and tension headaches are episodic and tend to peak over several hours. New and persisting, progressively severe headaches raise concerns of tumor, abscess, or mass lesion.

Look for important signs (red flags) that warn of headaches needing prompt investigation such as sudden onset “like a thunderclap,” onset after age 50 years, and associated symptoms such as fever and stiff neck (Box 24-4).^{11,27–29} Examine for papilledema and focal neurologic signs.²⁶

Ask about any associated symptoms such as double vision, visual changes, weakness, or loss of sensation. Is there fever, stiff neck, or a parameningeal focus like ear, sinus, or throat infection that may signal meningitis?³⁰

Box 24-4. Headache Warning Signs

- Progressively frequent or severe over a 3-month period
- Sudden onset like a “thunderclap” or “the worst headache of my life”
- New onset after age 50 years
- Aggravated or relieved by change in position
- Precipitated by Valsalva maneuver or exertion
- Associated symptoms of fever, night sweats, or weight loss
- Presence of cancer, HIV infection, or pregnancy
- Recent head trauma
- Change in pattern from past headaches
- Lack of a similar headache in the past
- Associated papilledema, neck stiffness, or focal neurologic deficits

Thunderclap headaches reaching maximal intensity over several minutes occur in 70% of patients with subarachnoid hemorrhage and are often preceded by a sentinel leak headache from a vascular leak into the subarachnoid space.²⁶

Ask about nausea and vomiting.

Nausea and vomiting are common with migraine, but also occur with brain tumors and subarachnoid hemorrhage.

Is there a prodrome of unusual feelings such as euphoria, craving for food, fatigue, or dizziness?

Approximately 60% to 70% of patients with migraine have a symptom prodrome prior to onset. About a third experience a visual aura, such as spark photopsias (flashes of light),

fortifications (zig-zag arcs of light), and scotomas (areas of visual loss with surrounding normal vision).

Does the patient report an aura with neurologic symptoms, such as change in vision, numbness, or weakness?

Note that, due to increased risk of ischemic stroke and cardiovascular disease, the World Health Organization advises women with migraines over age 35 years and women with migraines with aura avoid use of estrogen–progestin contraceptives.^{31–34}

Ask if coughing, sneezing, or changing the position of the head affects the headache. If head position affects the headache, ask if leaning forward or lying down increases the headache, or if lying down increases the headache.

Valsalva maneuvers and leaning forward may increase pain from acute sinusitis. Valsalva and lying down may increase pain from mass lesions due to changing intracranial pressure.

Is there any overuse of analgesics, ergotamines, or triptans?

Medication for overuse headache may cause headache if present ≥ 15 days a month for 3 months and reverts to < 15 days a month when the medication is discontinued.³⁵

Ask about family history.

Genetic inheritance is present in 30% to 50% of patients with migraine.^{24,36}

After your usual open-ended assessment, ask the patient to point to the area of pain or discomfort.

Unilateral headache occurs in migraine and cluster headaches.^{10,24} Tension headaches often arise in the temporal areas; cluster headaches may be retro-orbital.

Dizziness or Lightheadedness

As you learned in [Chapter 13](#), Ears and Nose, *dizziness* and *lightheadedness* are common, somewhat vague, complaints that prompt a more specific history and neurologic examination, with emphasis on detection of nystagmus and focal neurologic signs. Especially in older patients, ask about medications.

Feeling lightheaded, weak in the legs, or about to faint point to presyncope from vasovagal stimulation, orthostatic hypotension, arrhythmia, or side effects from blood pressure and other medications.

See [Table 16-3](#), Syncope and Similar Disorders, pp. 542–545, in [Chapter 16](#), Cardiovascular System.

Does the patient feel faint or about to fall or pass out (*presyncope*)? Or unsteady and off balance (*dysequilibrium* or *ataxia*)? Or is there *vertigo*, a spinning sensation within the patient or of the surroundings? If there is true vertigo, establish the time course of symptoms, which helps distinguish among the different types of peripheral vestibular disorders. Although these distinctions are helpful, note that patients may have difficulty describing their symptoms and distinguishing between these categories of dizziness.

Vertigo often reflects vestibular disease, usually from peripheral causes in the inner ear such as benign positional vertigo, labyrinthitis, or Ménière disease.³⁷

See [Table 13-1](#), Dizziness and Vertigo, p. 413, in [Chapter 13](#), Ears and Nose, for distinguishing symptoms and time course.

If there are localizing symptoms or signs like double vision (*diplopia*), difficulty forming words (*dysarthria*), or problems with gait or balance (*ataxia*), investigate the central causes of vertigo.

Ataxia, diplopia, and dysarthria are suspicious for *vertebrobasilar* TIA or stroke.^{38–43} Also consider posterior fossa tumor and migraine with brainstem aura.

See [Table 24-6](#), Types of Stroke, pp. 918–919.

Weakness

Complaints of weakness may have different meanings, including fatigue, apathy, drowsiness, or actual loss of strength. True motor weakness can arise from lesions affecting the CNS, a peripheral nerve, the neuromuscular junction, or a muscle. Time course and location are especially relevant. Is the onset sudden, gradual or subacute, or chronic, over a long period of time?

Abrupt onset of motor and sensory deficits occurs in *TIA* and *stroke*.^{38–43} Progressive but rapid development of lower extremity weakness followed by upper extremity weakness suggests Guillain–Barré syndrome.⁴⁴ Chronic, more gradual, progression of weakness may be seen from expanding tumors or amyotrophic lateral sclerosis (ALS).

What areas of the body are involved? Is the weakness generalized, or focal to the face or a limb? Does it involve one side of the body or both sides? What movements are affected? As you listen to the patient’s story, identify the patterns below:

- *Proximal*—in the shoulder and/or hip girdle, for example
- *Distal*—in the hands and/or feet
- *Symmetric*—in the same areas on both sides of the body
- *Asymmetric*—types of weakness include *focal*, in a portion of the face or extremity; *monoparesis*, in an extremity; *paraparesis*, in both lower extremities; and *hemiparesis*, in one side of the body

Focal or asymmetric weakness has both central (ischemic, thrombotic, or mass lesions) and peripheral causes ranging from nerve injury to the neuromuscular junction disorders to myopathies.

To identify *proximal weakness*, ask about difficulty with movements such as combing hair, reaching up to a shelf, getting up out of a chair, or climbing stairs. Does the weakness get worse with repetition and improve after rest (suggesting myasthenia gravis)? Are there associated sensory or other symptoms?

Proximal limb weakness, when symmetric with intact sensation, occurs in myopathies from alcohol, drugs like glucocorticoids, and inflammatory muscle disorders like polymyositis and dermatomyositis. In the neuromuscular junction disorder myasthenia gravis, there is proximal weakness that gets worse with effort (fatigability), often with associated *bulbar symptoms* such as diplopia, ptosis, dysarthria, and dysphagia.^{45,46}

To identify *distal weakness*, ask about hand strength when opening a jar or using scissors or buttoning buttons, or problems tripping when walking.

Bilateral predominantly distal weakness, often with sensory loss, suggests a polyneuropathy, as in diabetes.

Numbness or Abnormal or Absent Sensation

In a patient who reports numbness, ask the patient to be more precise. Is there tingling like “pins and needles,” called *paresthesia*, distorted sensations (*dysesthesias*), or is sensation reduced or completely absent?

Sensory changes can arise at several levels: local nerve compression, or “*entrapment*,” can cause hand numbness in distributions specific to the median, ulnar, or radial nerve; nerve root compression can cause dermatomal sensory loss from vertebral bone spurs or herniated discs; or central lesions from stroke or multiple sclerosis can cause hemianesthesia.

With dysesthesias, light touch or pinprick, for example, may cause a burning or irritating sensation. Burning pain occurs in painful sensory neuropathies from conditions like diabetes.^{47,48}

Establish the pattern of sensory loss. Is there a stocking-glove distribution? Are sensory deficits patchy, nondermatomal, and occurring in more than one limb?

A pattern of stocking, then glove, sensory loss occurs in polyneuropathies, especially from diabetes; multiple patchy areas of sensory loss in different limbs suggest mononeuritis multiplex, seen in vasculitis and rheumatoid arthritis.

Fainting and Blacking Out (Near-Syncope and Syncope)

Patient reports of fainting or “passing out” are common and warrant a meticulous history to guide management and possible hospital admission.⁴⁹

Begin by finding out whether the patient has actually lost consciousness. Did the patient hear external noise or voices throughout the episode, feel light-headed or weak, but fail to actually lose consciousness, consistent with *near syncope* or *presyncope*? Or did the patient actually experience complete loss of consciousness, a more serious symptom representing true *syncope*, defined as a sudden but temporary loss of consciousness and postural tone from transient global hypoperfusion of the brain? Seizures may be confused with syncope, but impairment of consciousness in seizure results from disordered neuronal firing rather than hypoperfusion of brain tissue.

Causes include “neurocardiogenic” conditions such as vasovagal syncope, postural tachycardia syndrome, carotid sinus syncope, and orthostatic hypotension, and cardiac disease causing arrhythmias, especially ventricular tachycardia and bradyarrhythmias.⁵⁰ Stroke or TIA are unlikely causes of syncope, though strokes affecting the reticular activating system can impair consciousness.

Elicit a complete description of the event. What was the patient doing when the episode occurred? Was the patient standing, sitting, or lying down? Were there any triggers or warning symptoms? How long did the episode last? Could voices still be heard? Importantly, were onset and offset slow or fast? Were there any palpitations? Is there a history of heart disease?

The presence of a history of heart disease has a sensitivity for a cardiac cause of more than 95% (with a specificity of ~45%).⁴⁹

In vasovagal syncope, the most common cause of syncope, look for the prodrome of nausea, diaphoresis, and pallor triggered by a fearful or unpleasant event, then vagally mediated hypotension, often with slow onset and offset. In syncope from arrhythmias,

onset and offset are often sudden, reflecting loss and recovery of cerebral perfusion.

Try to interview any witnesses. Consider the possibility of a seizure based on the features described in the following section, especially if the onset was abrupt and without warning.

Seizures

Patients may report “spells” or episodes of losing consciousness that raise suspicion of *seizure*, a sudden excessive electrical discharge from cortical neurons. Seizures may be related to a genetic disorder, symptomatic, with an identifiable cause, or idiopathic. A careful history is important to rule out other causes of loss of consciousness and acute symptomatic seizures that have discernible explanations.

See Table 24-7, Seizure Disorders, pp. 920–921.

If there is more than one seizure, consider *epilepsy*, defined as two or more seizures that are not provoked by other illnesses or circumstances.^{51,52} The incidence of epilepsy in the United States is 3%. There are many genetic forms of epilepsy, which are more common in infants and children; the neurologic examination may be normal. In older adults, epilepsy may have a structural cause, for example a brain tumor. In more than 60% to 70% of affected patients, no cause is identified. Epilepsy does not always involve loss of consciousness, depending on the type.

Common causes of acute symptomatic seizures include head trauma; alcohol, cocaine, and other drugs; withdrawal from alcohol, benzodiazepines, and barbiturates; metabolic insults from low or high glucose or low calcium or sodium; acute stroke; and meningitis or encephalitis.⁵³

Seizures are usually classified as focal or generalized, based on the location in the cortex of the initial seizure focus. If available, ask a witness how the patient looked before, during, and after the episode. Was there any seizure-like movement of the arms or legs? Any incontinence of the bladder or bowel? What about any drowsiness or impaired memory after the event suggestive of a postictal state?

Tonic–clonic motor activity, bladder or bowel incontinence, and an altered level of consciousness after a seizure episode (*postictal state*) characterize generalized seizures. Unlike syncope, tongue biting or bruising of limbs may occur.

Ask about age at onset, frequency, change in frequency or symptom pattern, and use of medications, alcohol, or illicit drugs. Check for any history of head injury.

Generalized epilepsy syndromes usually begin in childhood or adolescence; adult-onset seizures are usually partial.

Tremors or Involuntary Movements

Tremor, “a rhythmic oscillatory movement of a body part resulting from the contraction of opposing muscle groups,” is the most common movement disorder.^{54,55} It may be an isolated finding or part of a neurologic disorder. Ask about any tremor, shaking, or body movements that the patient seems unable to control. Does the tremor occur at rest? Does it get worse with voluntary intentional movement or with sustained postures?

See Table 24-8, Tremors and Involuntary Movements, pp. 922–923.

Low-frequency unilateral resting tremor, rigidity, bradykinesia, and postural instability typify Parkinson disease.^{56,57} *Essential tremor* is a high-frequency, bilateral, upper extremity tremor that occur with both limb movement and sustained posture and subsides when the limb is relaxed; head, voice, and leg tremor may also be present.⁵⁵

Distinct from these symptoms is restless legs syndrome, present in 6% to 12% of the U.S. population, described as an unpleasant sensation in the legs, especially at night, that gets worse with rest and improves with movement of the symptomatic limb(s).^{58,59}

Reversible causes of restless legs syndrome include pregnancy, renal disease, and iron deficiency.⁶⁰

PHYSICAL EXAMINATION: GENERAL APPROACH

As you interview the patient, remember the dual goals of your assessment: localizing the lesion(s) and identifying the underlying pathophysiology causing the patient's symptoms. Once again, these questions are answered iteratively as you learn about the patient from your neurologic findings. As you acquire the skills of nervous system examination, it is important to test your findings against those of your teachers and neurologists to refine your clinical expertise. When you conduct the neurologic examination, it is advisable to adopt a fixed routine or examination sequence to minimize omission of one of its important components. Whether you perform a comprehensive or screening examination, organize your thinking into five categories: (1) mental status, speech, and language; (2) cranial nerves (CNs); (3) motor system; (4) sensory system; and (5) reflexes.

The neurologic examination begins as soon as the patient enters the room. An abnormal gait, for example, may provide an important clue to the neurologic diagnosis even before you begin taking a history. While talking, you may detect aphasia—difficulty producing or understanding language. By observing the patient's natural behavior, you may notice weakness on one side of the face while speaking or an intermittent tremor in the hands while they rest in the patient's lap.

The pattern of deficits identified on examination can be especially helpful for localizing the lesion. If there is weakness, for example, is it symmetric or affecting only one side of the body? Is the weakness restricted to the distribution of a single peripheral nerve, or instead only to a spinal nerve root? Start by grouping your findings into patterns of central or peripheral disorders. Remember that accompanying upper motor neuron or lower motor neuron signs may help. For example, look for fasciculations or atrophy alongside weakness to suggest a peripheral disorder, or hyperreflexia to suggest a central disorder.

In many neurologic conditions the neurologic examination may be normal, as when a patient recovers from attacks of epilepsy or a TIA. In some neurologic diseases such as migraine, normal findings are expected—

abnormal findings would trigger alarm and further evaluation. In some instances, symptoms in the absence of findings would raise concern, as with a TIA.

The amount of detail in an appropriate neurologic examination varies widely. In healthy patients, your examination will be relatively brief, as outlined in the Screening Neurologic Examination recommended by the American Academy of Neurology (Box 24-5). If the patient complains of neurologic symptoms or if you detect abnormal findings, your examination should be more comprehensive. Recognize that neurologists use many additional techniques in specific situations.

As you become more skilled at performing the neurologic examination, you will integrate the neurologic examination with other parts of the examination for efficiency. Survey the patient's mental status and speech during the interview even if you do more detailed testing later during the neurologic examination. Assess the CNs as you examine the head and neck, and any neurologic abnormalities in the arms and legs as you evaluate the peripheral vascular and musculoskeletal systems. Chapter 4 provides an outline for this kind of integrated approach. Think about, describe, and record your findings, however, in terms of the nervous system as a whole.

See Box 4-8, Physical Examination: Suggested Sequence and Positioning in Chapter 4, Physical Examination, p. 125.

Box 24-5. American Academy of Neurology: Guidelines for a Screening Neurologic Examination

A screening neurologic examination that is sufficient for detection of significant neurologic disease should be performed in all patients, even those without neurologic complaints.⁶¹ Although the screening examination sequence may vary, it should cover the major components of the full examination—mental status, cranial nerves (CNs), motor system (strength, gait, and coordination), sensation, and reflexes. One example of a screening examination is given here.

Mental Status (level of alertness, appropriateness of responses, orientation to date and place)

Cranial Nerves

- Visual acuity
- Pupillary light reflex

- Eye movements
- Hearing
- Facial strength (smile, eye closure)
- Speech

Motor Function

- Strength (shoulder abduction, elbow flexion/extension, wrist extension, finger abduction, hip flexion, knee flexion/extension, ankle dorsiflexion)

Reflexes

- Deep tendon reflexes (biceps, patellar, Achilles)
- Plantar responses

Sensation (one modality at toes—can be light touch, pain, temperature, vibration, or proprioception)

Coordination (fine finger movements, finger-to-nose or finger-to-chin)

Gait (casual and tandem)

Note: If there is reason to suspect neurologic disease based on the patient's history or the results of any components of the screening examination, a more complete neurologic examination may be necessary.

Source: Safdieh JE et al. *Neurology*. 2019;92(13):619–626.

TECHNIQUES OF EXAMINATION

Key Components of the Examination of the Nervous System

- Assess mental status: level of alertness, language function (fluency, comprehension, repetition, and naming), memory (short-term and long-term), calculation, visuospatial processing, abstract reasoning.
- Test cranial nerves:
 - Test sense of smell (I)
 - Test visual acuity in each eye (II)
 - Inspect optic fundi with an ophthalmoscope (disc bulging, blurred margins, pallor, cup enlargement) (II)
 - Test visual fields by confrontation (visual field defects) (II)
 - Inspect size and shape of pupils (size, asymmetry) (II, III)
 - Test pupillary reactions to light (II, III)

- Check pupillary constriction, convergence, and lens accommodation (II, III)
- Test extraocular movements (asymmetry, weakness, palsy, nystagmus) (III, IV, VI)
- Palpate temporal and masseter muscles (motor weakness) (V)
- Test sensation in face (sensory loss) (V)
- Inspect face (asymmetry, lower lid droop, abnormal movements) (VII)
- Test muscles of facial expression: raise eyebrows, frown, close eyes tightly against resistance, show teeth, smile, puff cheeks (asymmetry) (VII)
- Assess gross hearing with whispered voice test (VIII)
- Determine hearing loss with tuning fork tests (Rinne and Weber if indicated) (VIII)
- Assess swallowing and palate/uvula movement (IX, X)
- Assess speech (articulation, voice quality) (V, VII, IX, X, XII)
- Test trapezii or sternocleidomastoid strength against resistance (weakness, asymmetry) (XI)
- Inspect and test tongue movement (deviation, atrophy, fasciculations) (XII)
- Assess the motor system for involuntary movements, muscle bulk, muscle tone (resistance to passive manipulation, pronator drift).
 - Test muscle strength:
 - Shoulder abduction (C5, C6—deltoid)
 - Elbow flexion (C5, C6—biceps and brachioradialis)/extension (C6, C7, C8—triceps)
 - Wrist flexion/extension (C6, C7, C8, radial nerve—extensor carpi radialis longus and brevis, extensor carpi ulnaris)
 - Finger extension (C7, C8, radial nerve—extensor digitorum)/abduction (C8, T1, ulnar nerve—first dorsal interosseous and abductor digiti minimi)
 - Thumb abduction (C8, T1, median nerve—abductor pollicis brevis)

- Hip flexion (L2, L3, L4—iliopsoas)/extension (S1—gluteus maximus)
- Knee flexion (L5, S1, S2—hamstrings)/extension (L2, L3, L4—quadriceps)
- Ankle dorsiflexion (L4, L5—tibialis anterior)/plantar flexion (S1—gastrocnemius, soleus)
- Assess coordination:
 - Rapid alternating movements
 - Rapid alternating arm movements
 - Rapid finger tapping
 - Point-to-point movements
 - Finger-to-nose test
 - Heel-to-shin test
 - Gait
 - Casual walk
 - Walk on toes and on heels
 - Walk heel to toe in a straight line (tandem)
- Assess position sense (Romberg test)
- Assess the sensory system for light touch, pain, temperature, proprioception, vibration, and discriminative sensation (stereognosis).
- Elicit muscle stretch reflexes:
 - Biceps reflex (C5, C6)
 - Triceps reflex (C6, C7)
 - Brachioradialis reflex (C5, C6)
 - Quadriceps (patellar) reflex (L2, L3, L4)
 - Achilles (ankle) reflex (primarily S1)
- Elicit cutaneous or superficial stimulation reflexes (abdominal reflex, plantar response, anal reflex).

Cranial Nerves

The examination of the CNs can be summarized as follows ([Box 24-6](#)).

Box 24-6. Summary: Cranial Nerves I–XII

I	Smell
II	Visual acuity, visual fields, and ocular fundi
II, III	Pupillary light reflex
III, IV, VI	Extraocular movements
V	Facial sensation (sensory) and jaw movements (motor)
V, VII	Corneal reflex
VII	Facial movements and strength
VIII	Hearing
IX, X	Swallowing and palatal movement, gag reflex
V, VII, X, XII	Voice and speech
XI	Shoulder and neck movements (head rotation, shoulder elevation)
XII	Tongue symmetry, position, and movement

Cranial Nerve I—Olfactory.

Test the sense of smell by presenting the patient with familiar nonirritating odors. First, make sure that each nasal passage is patent by compressing one side of the nose and asking the patient to sniff through the other. Then ask the patient to close both eyes. Occlude one nostril and test smell in the other with substances like coffee, soap, or vanilla. Avoid noxious odors like ammonia that might stimulate CN V. Ask the patient to identify each odor. Test smell on the other side. Normally the patient perceives odors on each side and identifies them correctly.

Loss of smell occurs in sinus conditions, head trauma, smoking, aging, use of cocaine, and *Parkinson disease*.

Cranial Nerve II—Optic.

Test visual acuity in each eye.

See Chapter 12, Eyes, for more detailed discussion of the techniques for examining Visual Acuity and Visual Fields, pp. 365–366; pupils, pp. 370–371; and the optic fundi using an ophthalmoscope, pp. 364–365.

Inspect the optic fundi with your ophthalmoscope, paying special attention to the optic discs.

Inspect each disc carefully for bulging and blurred margins (papilledema); pallor (optic atrophy); and cup enlargement

(glaucoma).

Test the visual fields by confrontation. Test each eye separately. When complaining of partial loss of vision, patients may not be able to distinguish between vision loss affecting a single eye and a *visual field defect* affecting both eyes. In stroke patients, for example, testing of both eyes may reveal a visual field defect such as *homonymous hemianopsia*. Testing only one eye would miss this finding. At least once, present stimuli on both the left and right sides of the face simultaneously to look for **extinction**.

See Table 12-2, Visual Field Defects, p. 384. Look for prechiasmal, or anterior, defects seen in glaucoma, retinal emboli, optic neuritis (visual acuity poor); bitemporal hemianopsias from defects at the optic chiasm, usually from pituitary tumor; and homonymous hemianopsias or quadrantanopsias in postchiasmal lesions, usually in the occipital, temporal, or parietal lobe, with associated findings of stroke (visual acuity normal).⁶²

Cranial Nerves II and III—Optic and Oculomotor.

Inspect the size and shape of the pupils and compare one side with the other. **Anisocoria**, or a difference of >0.4 mm in the diameter of one pupil compared to the other, is seen in up to 38% of healthy individuals. Test the *pupillary reactions to light*.

See Table 12-6, Pupillary Abnormalities, p. 388. If the large pupil reacts poorly to light or anisocoria worsens in light, the large pupil has abnormal pupillary constriction, seen in CN III palsy. Consider intracranial aneurysm if the patient is awake and transtentorial herniation if the patient is comatose.

Also check the *near response* (p. 359), which tests pupillary constriction (pupillary constrictor muscle), convergence (medial rectus muscles), and accommodation of the lens (ciliary muscle).

If anisocoria worsens in darkness, with normal pupillary reaction to light but abnormal pupillary dilation in one eye, this suggests *Horner syndrome* affecting sympathetic innervation.⁶³

Cranial Nerves III, IV, and VI—Oculomotor, Trochlear, and Abducens.

Test the *extraocular movements* in the six cardinal directions of gaze and look for loss of conjugate movements in any of the six directions. Check convergence of the eyes. Ask patients if they experience **diplopia** when testing. Ask which direction of gaze makes the diplopia worse and inspect the eyes closely for asymmetric deviation of movement. Determine if the diplopia is *monocular* or *binocular* by asking the patient to cover one eye, then the other.

See Chapter 12, Eyes, pp. 360–361, for a more detailed discussion of testing extraocular movements.

See Table 12-7, Dysconjugate Gaze, p. 389. Monocular diplopia is seen in problems with glasses or contact lenses, or ocular problems such as cataracts or astigmatism. Binocular diplopia occurs in CN III, IV, and/or VI neuropathy (40% of patients), internuclear ophthalmoplegia, myasthenia gravis, and eye muscle disorders including trauma and thyroid ophthalmopathy.⁶⁴

Identify any **nystagmus**, an involuntary jerking movement of the eyes with quick and slow components. Note the direction of gaze in which it appears, the plane of the nystagmus (*horizontal, vertical, rotary, or mixed*), and the direction of the *fast* and *slow* components. Nystagmus is named for the direction of the fast component (e.g., left-beating nystagmus). Ask the patient to fix vision on a distant object and observe if the nystagmus increases or decreases.

See Table 24-9, Nystagmus, pp. 924–925. Nystagmus is seen in cerebellar disease (increases with retinal fixation, may be accompanied by ataxia and dysarthria), vestibular disorders (decreases with retinal fixation), and internuclear ophthalmoplegia.

Look for **ptosis** (drooping of the upper eyelids) by observing where on the eye the eyelid falls in relationship to the iris and pupil (Fig. 24-9). A slight difference in the width of the palpebral fissures is a normal variant in approximately one-third of patients.

Ptosis is seen in third nerve palsy (CN III), Horner syndrome (ptosis, miosis, forehead anhidrosis), or myasthenia gravis.



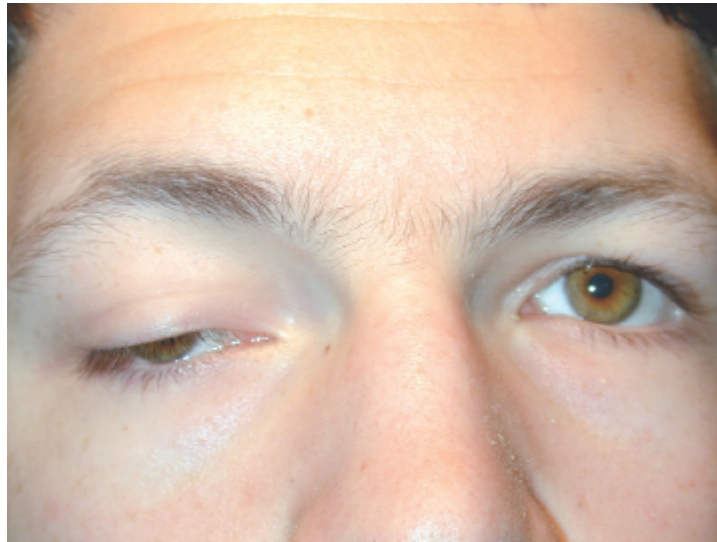

FIGURE 24-9. Right upper eyelid ptosis from CN III palsy. (From Savino PJ, Danesh-Meyer HV. *Neuro-Ophthalmology*. 3rd ed. Wolters Kluwer; 2019, [Fig. 10-1a](#).)

Cranial Nerve V—Trigeminal

Motor. While palpating the temporal and masseter muscles in turn, *ask the patient to firmly clench the teeth* ([Figs. 24-10](#) and [24-11](#)). Note the strength of muscle contraction. Ask the patient to open and move the jaw from side to side.



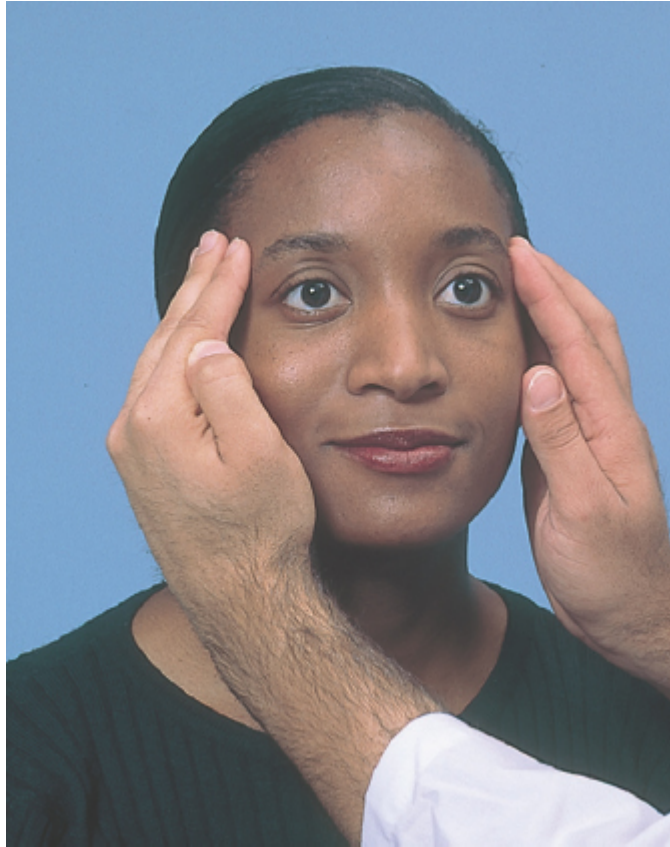

FIGURE 24-10. Palpating the temporal muscles.



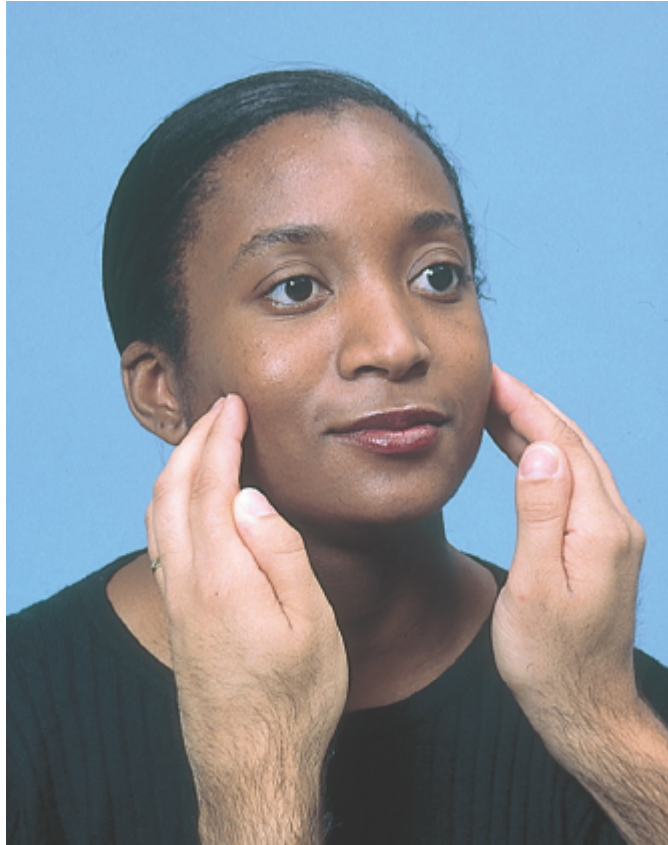

FIGURE 24-11. Palpating the masseter muscles.

Difficulty clenching the jaw or moving it to the opposite side suggests masseter and lateral pterygoid weakness, respectively. Jaw deviation during opening points to weakness on the deviating side.

Look for unilateral weakness in CN V pontine lesions; bilateral weakness in bilateral hemispheric disease.

CNS patterns from stroke include ipsilateral facial and body sensory loss from contralateral cortical or thalamic lesions; ipsilateral face, but contralateral body sensory loss in brainstem lesions.

Sensory. After explaining what you plan to do, test sensation for each of the three divisions of CN V on each side using the circled areas in [Figure 24-12](#). The patient's eyes should be closed. Test for *light touch* by using a fine wisp of cotton. Ask the patient to respond whenever you touch the skin. Test for

pain sensation using a suitable sharp object such as a pin. You can create a sharp wood splinter by breaking or twisting a cotton swab. To avoid transmitting infection, use a new object for each patient. While testing, occasionally substitute the blunt end for the point as a contrasting stimulus. Ask the patient to report whether each stimulus is “sharp” or “dull” and to compare sides. If you detect sensory loss, confirm it by testing *temperature sensation*. Two test tubes, filled with hot and ice-cold water, are the traditional stimuli. You can also use a tuning fork, which usually feels cool, and make it warm or cool with running water. Dry it, then touch the skin and ask the patient to identify “hot” or “cold.”

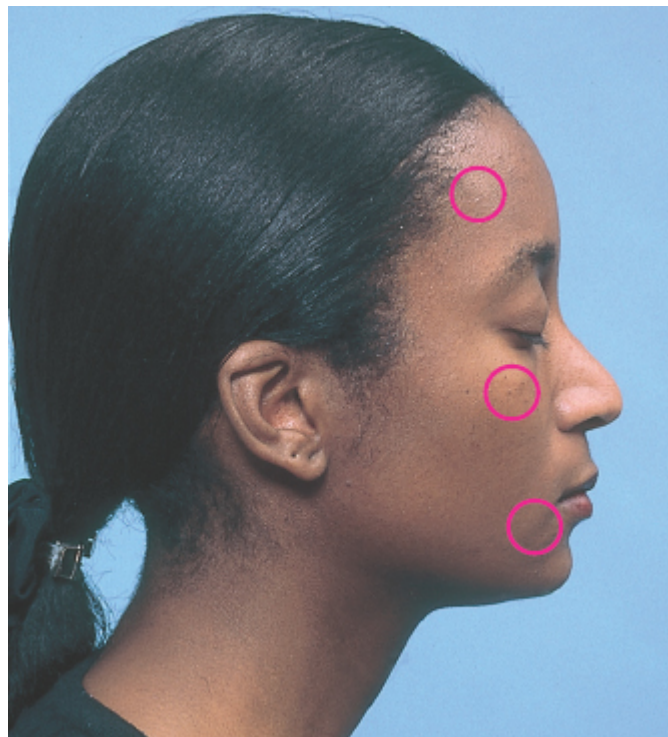

FIGURE 24-12. Areas for testing sensation of the three divisions of CN V.

Isolated sensory loss occurs in peripheral nerve disorders, including lesions of the trigeminal nerve (CN V).

Cranial Nerve VII—Facial.

Inspect the face both at rest and during conversation with the patient. Note any asymmetry, often visible in the nasolabial folds, and observe any tics or other abnormal movements.

Flattening of the nasolabial fold and drooping of the lower eyelid suggest facial weakness.

Ask the patient to:

1. Raise both eyebrows
2. Frown
3. Close both eyes tightly so that you cannot open them. Test muscular strength by trying to open them, as illustrated in [Figure 24-13](#).
4. Show both upper and lower teeth
5. Smile
6. Puff out both cheeks



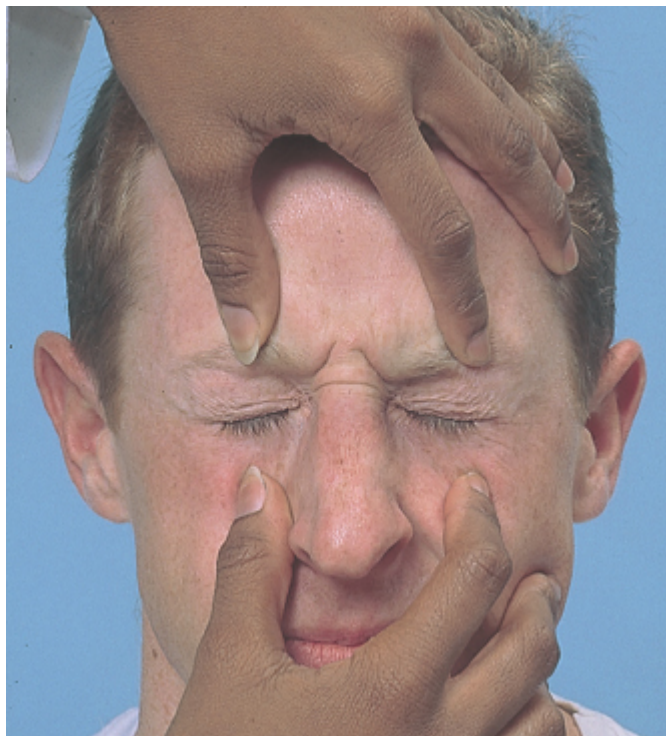

FIGURE 24-13. Testing the eye muscle strength.

A peripheral injury to CN VII, as seen in Bell palsy, affects both the upper and lower face; a central lesion affects mainly the

lower face. Loss of taste, hyperacusis, and increased or decreased tearing can also occur in Bell palsy.⁶⁵

See [Table 24-10](#), Types of Facial Paralysis, p. 926.

In unilateral facial paralysis, the mouth droops on the paralyzed side when the patient smiles or grimaces.

Cranial Nerve VIII—Vestibulocochlear.

Assess gross hearing with the whispered voice test. Ask the patient to repeat numbers whispered into one ear while blocking or rubbing your fingers next to the contralateral ear.

See [Whispered Voice Test for Auditory Acuity](#) in [Chapter 13](#), Ears and Nose, p. 407.

The whispered voice test is both sensitive (>90%) and specific (>80%) when assessing presence or absence of hearing loss.⁶⁶

If hearing loss is present, determine if the loss is *conductive*, from impaired “air through ear” transmission, or *sensorineural*, from damage to the cochlear branch of CN VIII. Test for *air and bone conduction*, using the Rinne test, and *lateralization*, using the Weber test.

See techniques for Weber and Rinne tests in [Chapter 13](#), Ears and Nose, pp. 407–408, and [Table 13-4](#), Patterns of Hearing Loss, p. 417.

Excess cerumen, otosclerosis, and *otitis media* cause conductive hearing loss; *presbycusis* from aging is usually from sensorineural hearing loss.

Disorders that affect the vestibular function of CN VIII may produce nystagmus. For caloric stimulation testing of comatose patients, see p. 895. Specific tests of the vestibular function of CN VIII are otherwise rarely included in the typical neurologic examination.

Vertigo with hearing loss and nystagmus typifies Ménière disease.

See Table 13-1, Dizziness and Vertigo in Chapter 13, Ears and Nose, p. 413, and Table 24-9, Nystagmus, pp. 924–925.

Cranial Nerves IX and X—Glossopharyngeal and Vagus.

Listen to the patient's voice. Is it hoarse, or does it have a nasal quality?

Is there difficulty in swallowing?

Ask the patient to say “ah” or to yawn as you watch the *movements of the soft palate and the pharynx*. The soft palate normally rises symmetrically, the uvula remains in the midline, and each side of the posterior pharynx moves medially, like a curtain. The slightly curved uvula seen occasionally as a normal variation should not be mistaken for a uvula deviated by a lesion of CN IX or X.

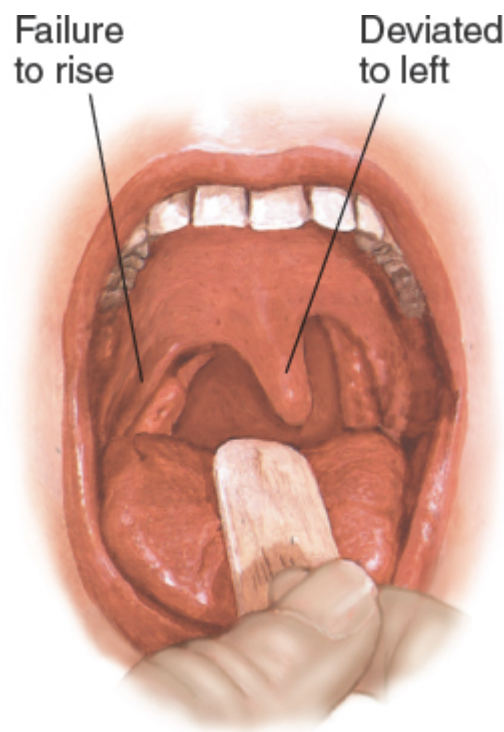

FIGURE 24-14. Weakness of the right palate leads to a deviation of the uvula to the left (unaffected side).

Hoarseness occurs in vocal cord paralysis; nasal voice in paralysis of the palate.

Difficulty swallowing suggests pharyngeal or palatal weakness.

The palate fails to rise with a bilateral lesion of CN X. In unilateral paralysis, one side of the palate fails to rise and, together with the uvula, is pulled toward the normal side (Fig. 24-14). For testing the gag reflex, see p. 900.

Cranial Nerve XI—Spinal Accessory.

Standing behind the patient, look for atrophy or fasciculations in the trapezius muscles, and compare one side with the other. **Fasciculations** are small irregular twitching movements affecting small groups of muscle fibers. *Ask the patient to shrug both shoulders upward against your hands* (Fig. 24-15). Note the strength and contraction of the trapezii.



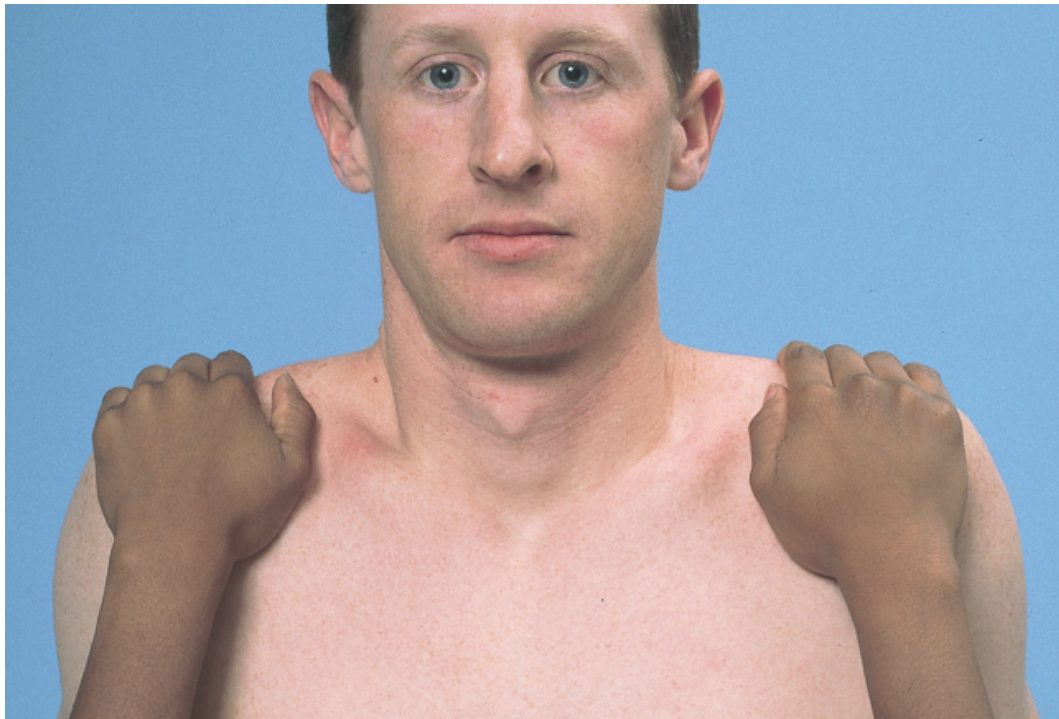

FIGURE 24-15. Testing trapezius strength.

In trapezius muscle paralysis, the shoulder droops, and the scapula is displaced downward and laterally.

Ask the patient to turn the head to each side against your hand (Fig. 24-16).

Observe the contraction of the opposite sternocleidomastoid (SCM) muscle and note the force of the movement against your hand.

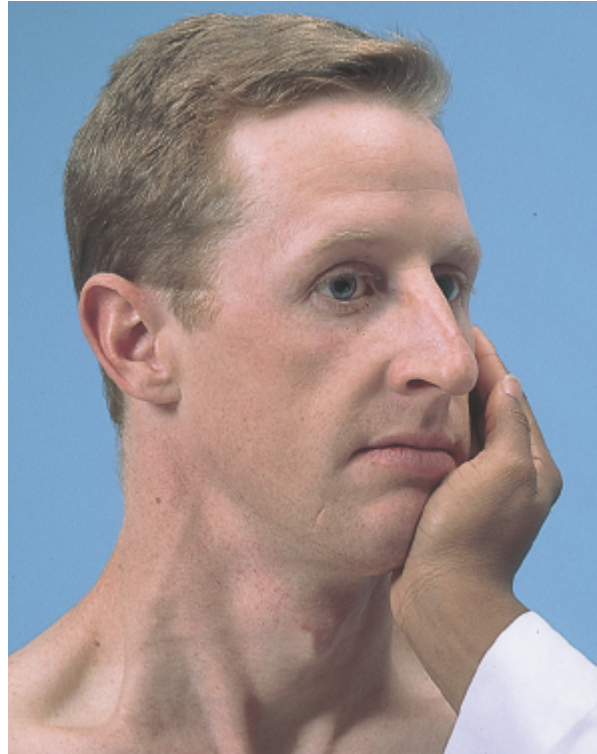

FIGURE 24-16. Testing sternocleidomastoid strength.

A supine patient with bilateral weakness of the SCM muscles has difficulty raising the head off the pillow.

Cranial Nerve XII—Hypoglossal.

Listen to the articulation of the patient's words. This relies on CNs V, VII, IX, and X, as well as XII. Inspect the patient's tongue as it lies resting on the floor of the mouth. Look for any atrophy or fasciculations. Some coarse, restless movements are normal. Then, with the patient's tongue protruded, look for asymmetry, atrophy, or deviation from the midline. Ask the patient to move the tongue from side to side and note the symmetry of the movement. In ambiguous cases, ask the patient to push the tongue against the inside of each cheek in turn as you palpate externally for strength.

For poor articulation, or *dysarthria*, see [Table 24-2, Disorders of Speech](#), p. 910. Tongue atrophy and fasciculations can be seen in patients with amyotrophic lateral sclerosis and a history of polio.

The protruded tongue deviates to the weak side. It deviates away from the side of the cortical lesion, and toward the side of a CN XII lesion.

Motor System

As you assess the motor system, focus on body position, involuntary movements, characteristics of the muscles (bulk, tone, and strength), and coordination. You can use this sequence for assessing overall motor function, or check each component in the arms, legs, and trunk in turn. If you detect an abnormality, identify the muscle(s) involved and determine if it is central or peripheral in origin. Learn which nerves innervate the major muscle groups.

Body Position.

Observe the patient's body position during movement and at rest.

Abnormal positions alert you to conditions such as mono- or hemiparesis from stroke. See Table 24-11, Abnormal Body Postures, p. 927.

Involuntary Movements.

Watch for involuntary movements such as tremors, tics, chorea, or fasciculations. Noting their location, quality, rate, rhythm, and amplitude can help characterize the type of movement. Observe their relation to posture, activity, fatigue, emotion, and distraction.

Patients with Parkinson disease may have a slow, "pill-rolling" resting tremor. See Table 24-8, Tremors and Involuntary Movements, pp. 922–923.

Muscle Bulk.

Inspect the size and contours of muscles. Do the muscles look flat or concave, suggesting loss of muscle bulk from **atrophy** or wasting? If so, is the process unilateral or bilateral? proximal or distal?

Atrophy is a sign of lower motor neuron pathology and can be seen in motor neuron disease, diseases affecting the nerve roots exiting the spinal cord (radiculopathy), or peripheral neuropathy.

When inspecting for atrophy, pay particular attention to the hands, shoulders, thighs, and calves. The spaces between the metacarpals, where the dorsal interosseous muscles lie, should be full or only slightly depressed ([Fig. 24-17](#)). The thenar and hypothenar eminences of the hands should be full and convex ([Fig. 24-18](#)). Mild atrophy of the hand muscles occurs in normal aging ([Figs. 24-19](#) and [24-20](#)).



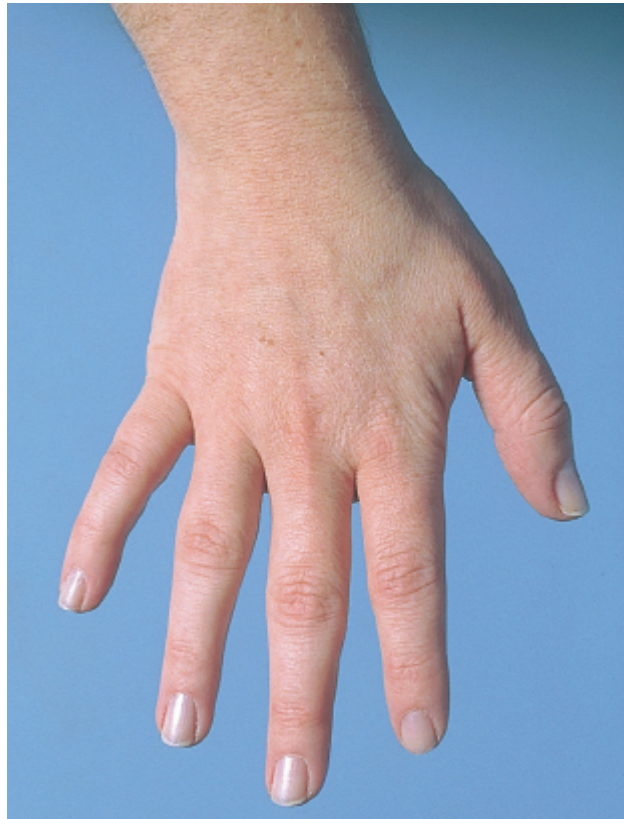

FIGURE 24-17. No interosseous atrophy—44-year-old woman.

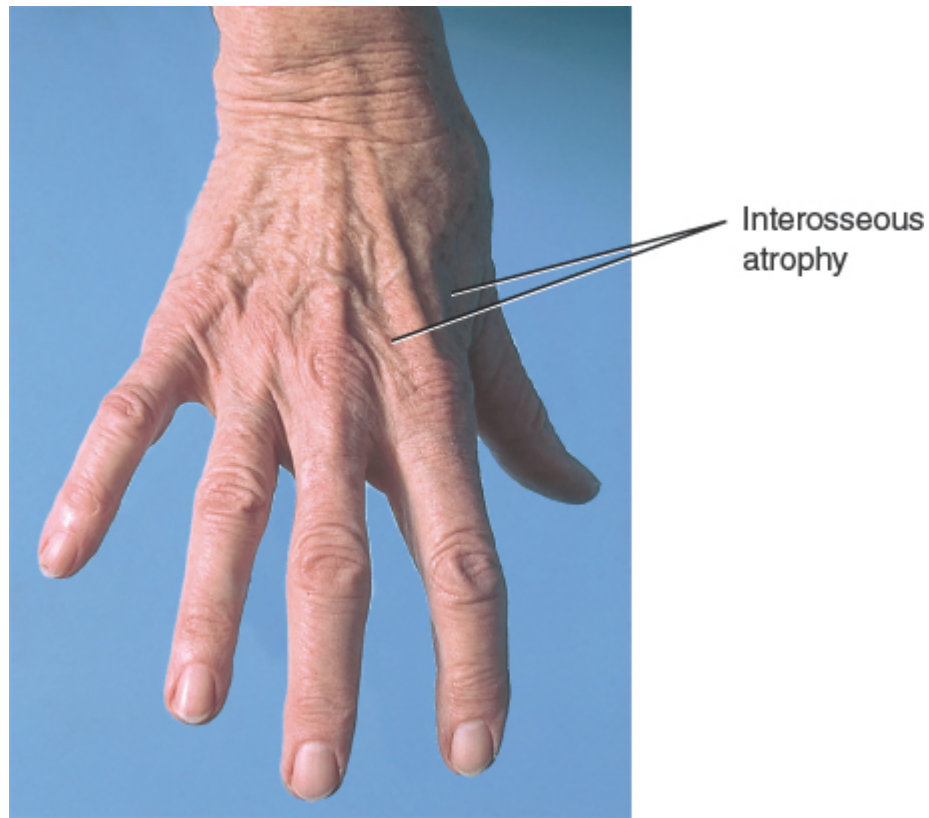

FIGURE 24-18. Interosseous atrophy—84-year-old woman.

Furrowing between the metacarpals and flattening of the thenar and hypothenar eminences (seen in median and ulnar nerve damage, respectively), suggest atrophy.

Hypertrophy is an increase in muscle bulk with normal or increased strength. In the Duchenne form of muscular dystrophy, weak muscles may exhibit pseudohypertrophy, an apparent increase in muscle bulk caused by increased fat and connective tissue replacing muscle.



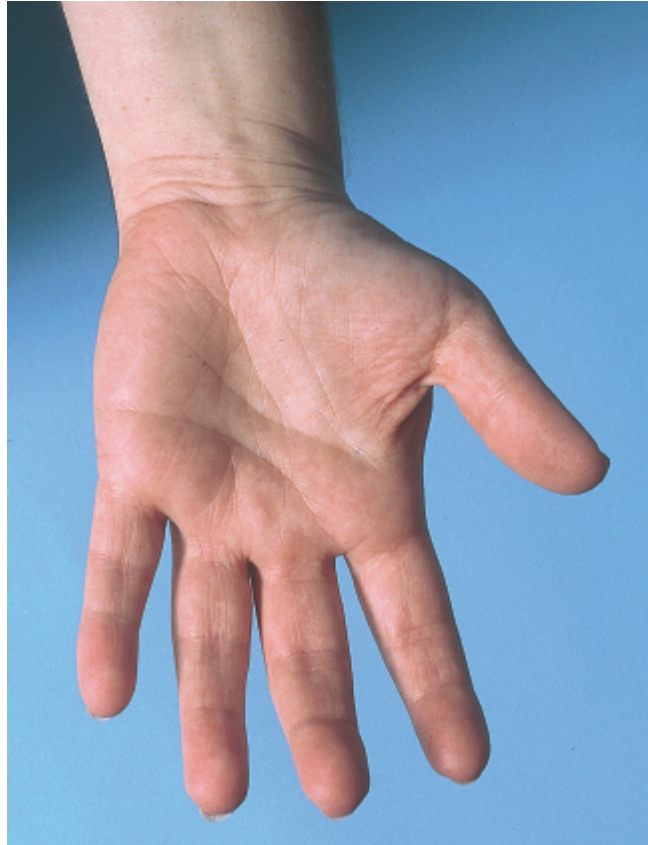

FIGURE 24-19. No hypothenar atrophy—44-year-old woman.

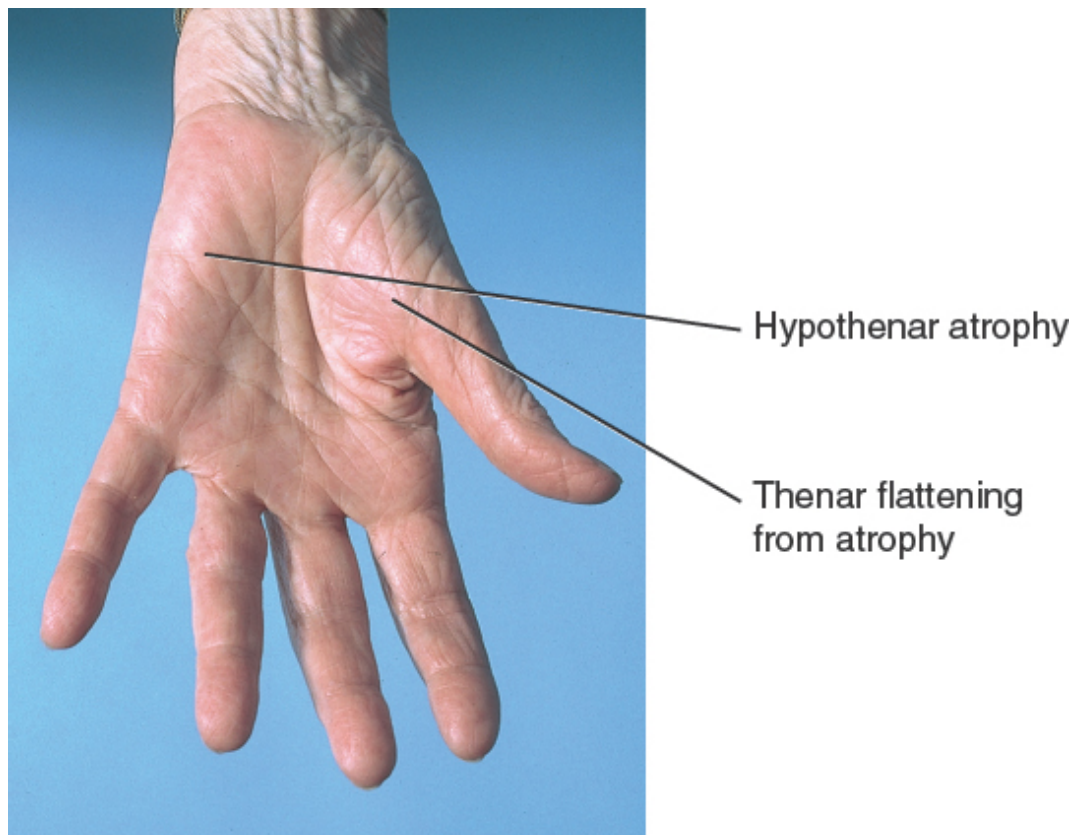

FIGURE 24-20. Hypothenar atrophy—84-year-old woman.

Inspect for fasciculations, another sign of lower motor neuron pathology, in atrophic muscles. Tapping on the muscles with a reflex hammer can stimulate fasciculations if they are not seen at rest.

Fasciculations with atrophy and muscle weakness suggest peripheral motor neuron disease. Diseases of the muscles themselves (*myopathy*) can also cause atrophy but do not cause fasciculations. Corticospinal tract injury can sometimes cause mild atrophy due to decreased muscle use.

Muscle Tone.

When a normal muscle with an intact nerve supply is relaxed voluntarily, it maintains a slight residual tension known as *muscle tone*. This is best assessed by feeling the muscle's resistance to passive stretch. Encourage the patient to relax. Hold one hand with yours and, while supporting the elbow, flex and extend the patient's fingers, wrist, and elbow, and put the shoulder through a moderate range of motion. With practice, you can combine these

actions into a single smooth movement. On each side, note muscle tone—the resistance offered to your movements. Patients who are tense may show increased resistance. With repeated practice, you will learn the feel of normal resistance.

Decreased resistance suggests disease of the PNS or cerebellum, or the acute stages of spinal cord injury. See Table 24-12, Disorders of Muscle Tone, p. 928.

If you suspect decreased resistance, hold the forearm and shake the hand loosely back and forth. Normally the hand moves back and forth freely but is not completely floppy.

Marked floppiness indicates muscle hypotonia or flaccidity, usually from a peripheral motor system disorder.

If resistance is increased, determine if it varies as you move the limb or persists throughout the range of movement and if it persists in both directions, for example, during both flexion and extension. Vary the speed at which you move the limb. Feel for any jerkiness in the resistance.

Spasticity is increased tone that is velocity-dependent and worsens at the extremes of range of motion. Resistance increases with more rapid movement. Spasticity is seen in central diseases affecting the corticospinal tract.

To assess muscle tone in the legs, support the patient's thigh with one hand, grasp the foot with the other, and flex and extend the patient's knee and ankle on each side. Note the resistance to moving the limb. (See also Figures 24-31 and 24-32, p. 876.)

Rigidity is increased tone that remains the same throughout the range of motion; it is not velocity dependent. Rigidity is seen in central disorders affecting the basal ganglia, such as *Parkinson disease*.

Test for Pronator Drift.

Have the patient hold both arms straight forward with palms up (Fig. 24-21). Normally patients hold this arm position well.

Pronator drift occurs when one forearm and palm turn inward and down (Fig. 24-22) and is both sensitive and specific for a corticospinal tract lesion in the contralateral hemisphere.

Downward drift of the arm with flexion of fingers and elbow is also seen.⁶⁷⁻⁷⁰ In loss of position sense the arms drift sideward or upward, sometimes with writhing movements of the hands; the patient may not recognize the displacement and when asked, corrects it poorly.



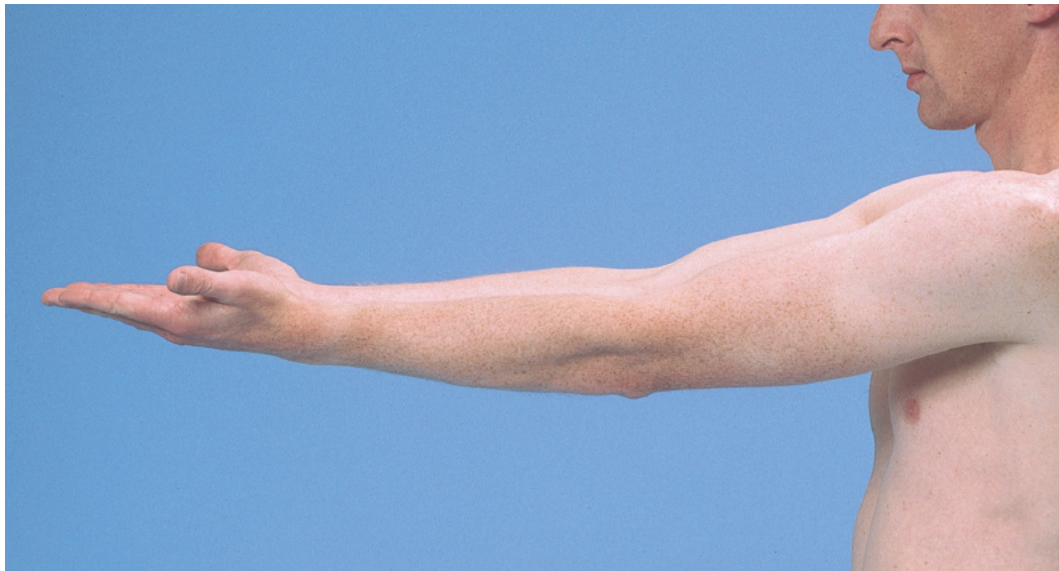

FIGURE 24-21. Testing for pronator drift.



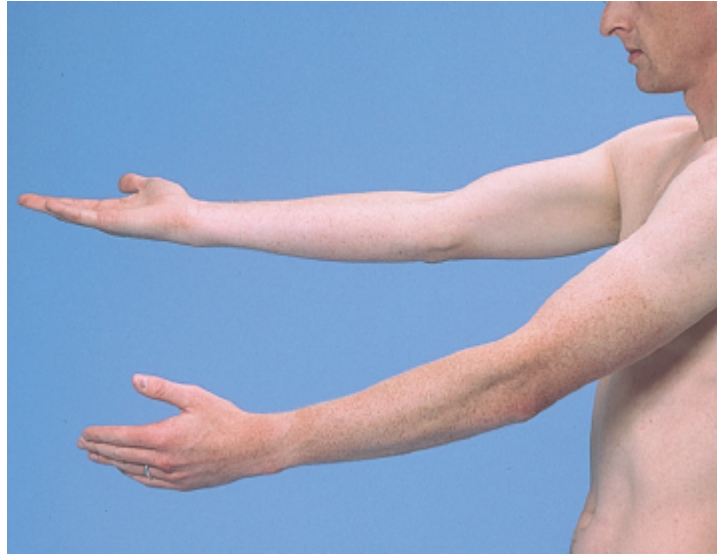

FIGURE 24-22. Positive test for pronator drift of left side.

Next, instruct the patient to keep the arms out and eyes shut and *tap the arms briskly downward*. The arms normally return smoothly to the horizontal position. This response requires muscular strength, coordination, and good position sense.

In cerebellar incoordination, the arm overshoots its original position and bounces.

Muscle Strength.

Normal strength varies widely, so your standard of normal should allow for factors like age, sex, and muscular training. The patient's dominant side is usually slightly stronger than the nondominant side, though differences can be hard to detect. Keep this difference in mind as you compare sides.

Impaired strength or weakness is called *paresis*. Absent strength is *paralysis*, or *plegia*. **Hemiparesis** refers to weakness of one side of the body; *hemiplegia* refers to paralysis of one side of the body. *Paraplegia* means paralysis of the legs; *quadriplegia* means paralysis of all four limbs.

Test muscle strength by asking the patient to actively resist your movement (Box 24-7). Remember that a muscle is strongest when shortest, and weakest when longest. Give the patient the advantage as you try to overcome the

resistance and judge true the muscle's true strength. Some patients give way during tests of muscle strength due to pain, misunderstanding of the test, an effort to help the examiner, conversion disorder, or malingering.

See Table 24-1, Disorders of the Central and Peripheral Nervous Systems, pp. 907–909.

Box 24-7. Scale for Grading Muscle Strength

Muscle strength is graded on a 0 to 5 scale:

- 5—Active movement against full resistance without evident fatigue. This is normal muscle strength.
- 4—Active movement against gravity and some resistance
- 3—Active movement against gravity
- 2—Active movement of the body part with gravity eliminated (planar motion)
- 1—A barely detectable flicker or trace of contraction
- 0—No muscular contraction detected

Source: Medical Research Council. Aids to the examination of the peripheral nervous system. London: Bailliere Tindall, 1986. Used with the permission of the Medical Research Council.

If the muscles are too weak to overcome resistance, test them against gravity alone or with gravity eliminated. When the forearm rests in a pronated position, for example, dorsiflexion at the wrist can be tested against gravity alone. When the forearm is midway between pronation and supination, extension at the wrist can be tested with gravity eliminated. Finally, if the patient fails to move the body part, observe or palpate for weak muscular contraction.

Many clinicians make further distinctions by adding plus or minus signs toward the stronger end of this scale. Thus, 4+ indicates good but not full strength, while 5– means a trace of weakness.

Methods for testing individual major muscle groups are described in the text that follows. A screening neurologic examination need not test all muscles depicted here. For all muscles, use your own comparable muscle groups to ensure you are accurately and fairly judging strength.

Also, be sure to isolate only the muscle group you intend to test. For example, when testing elbow flexion and extension you should support the patient's upper arm so that the shoulder muscles do not need to do any work.

The spinal root innervations and the muscles affected are shown in parentheses. To localize lesions in the spinal cord or the PNS more precisely, consult texts of neurology for specialized additional testing.

Test abduction at the shoulder (C5, C6—deltoid). Ask the patient to raise the arm from the side to shoulder level. Then press down firmly on the patient's upper arm with shoulder abducted ([Fig. 24-23](#)). Both arms can be tested simultaneously to aid in side-to-side comparison.



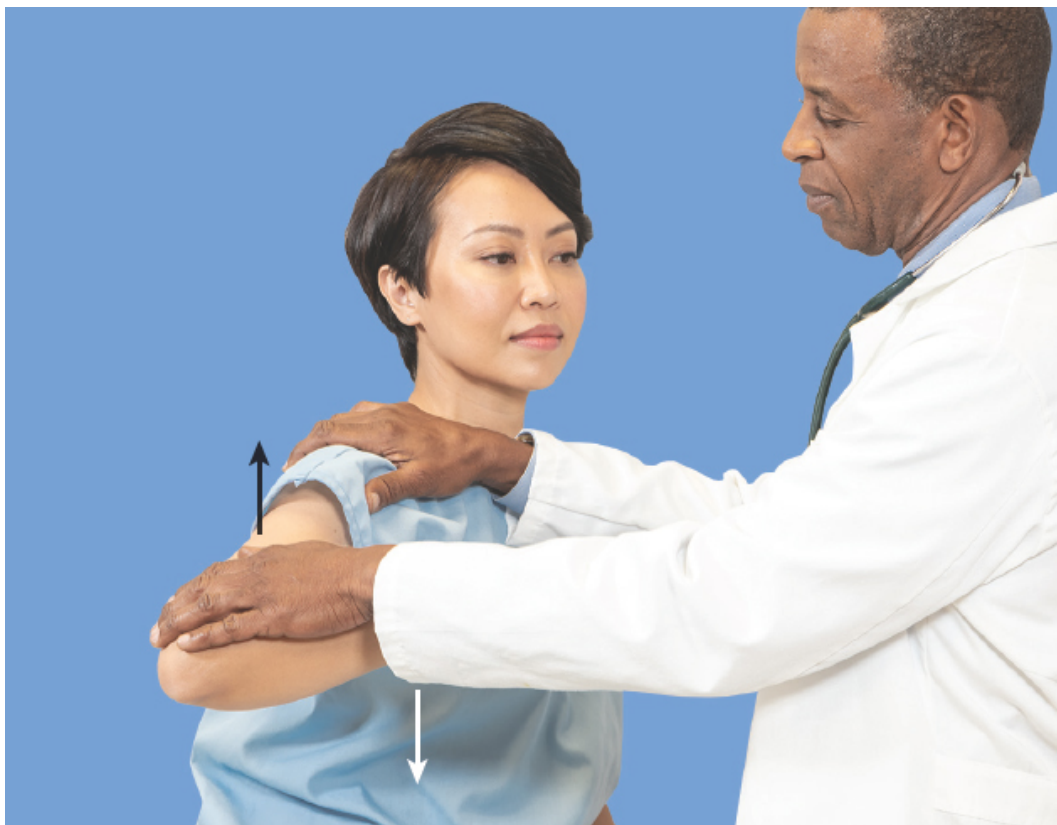

FIGURE 24-23. Testing shoulder abduction (C5, C6—deltoid).

Test elbow flexion (C5, C6—biceps and brachioradialis) *and extension* (C6, C7, C8—triceps) by having the patient pull ([Fig. 24-24](#)) and push ([Fig. 24-25](#)) against your hand.



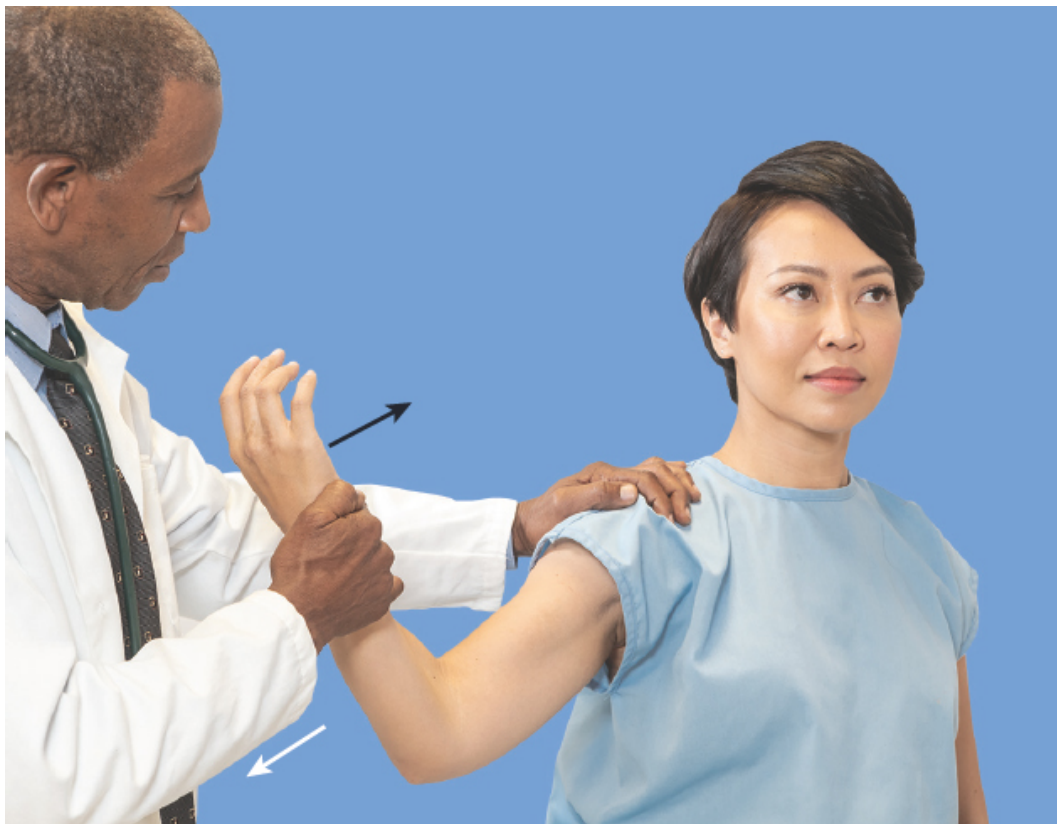

FIGURE 24-24. Testing elbow flexion (C5, C6—biceps, brachioradialis).



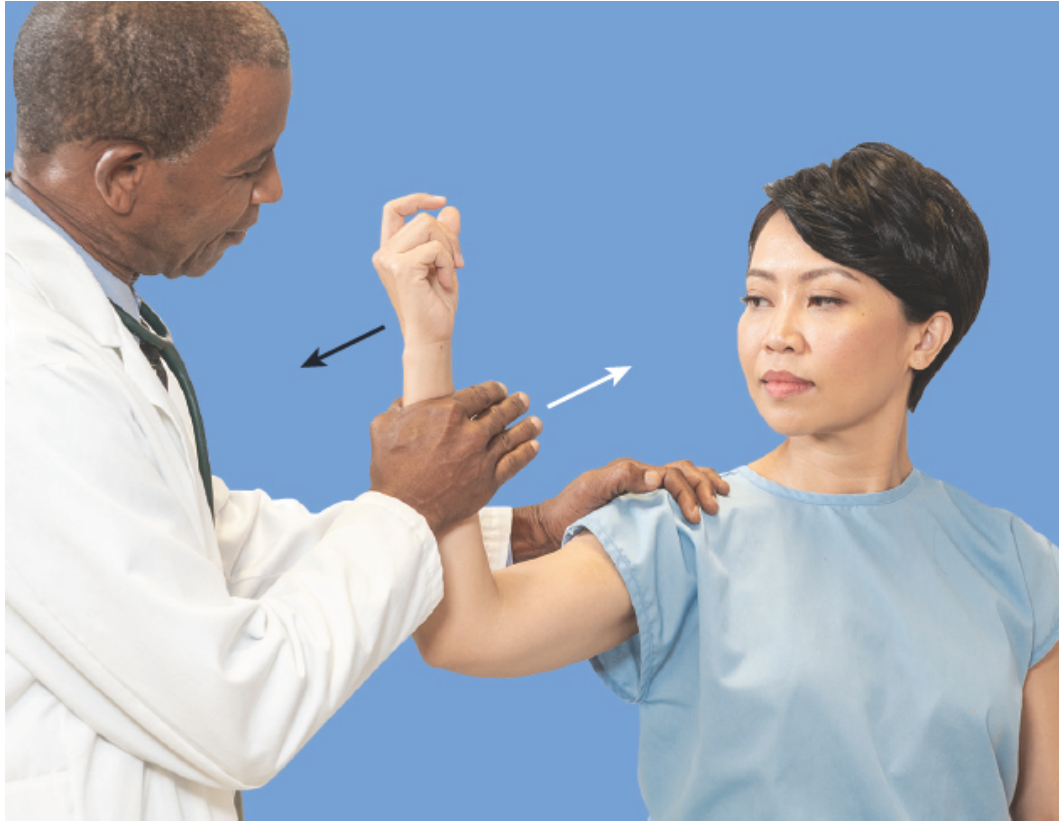

FIGURE 24-25. Testing elbow extension (C6, C7, C8—triceps).

Test extension at the wrist (C6, C7, C8, radial nerve—extensor carpi radialis longus and brevis, extensor carpi ulnaris) by asking the patient to make a fist and resist as you press down ([Fig. 24-26](#)). Or ask the patient to extend the forearms with fingers straight and palms up, then press the palms downward.

Wrist and finger extensor weakness is seen in peripheral radial nerve damage, and in the hemiplegia of CNS disease seen in stroke or multiple sclerosis.



FIGURE 24-26. Testing wrist extension (C6, C7, C8, radial nerve—extensor carpi radialis longus and brevis, extensor carpi ulnaris).

Test finger extension (C7, C8, radial nerve—extensor digitorum). Grasp the patient's forearm or palm with one hand. Use the fingers of your other hand to press down on the patient's outstretched fingers ([Fig. 24-27](#)).



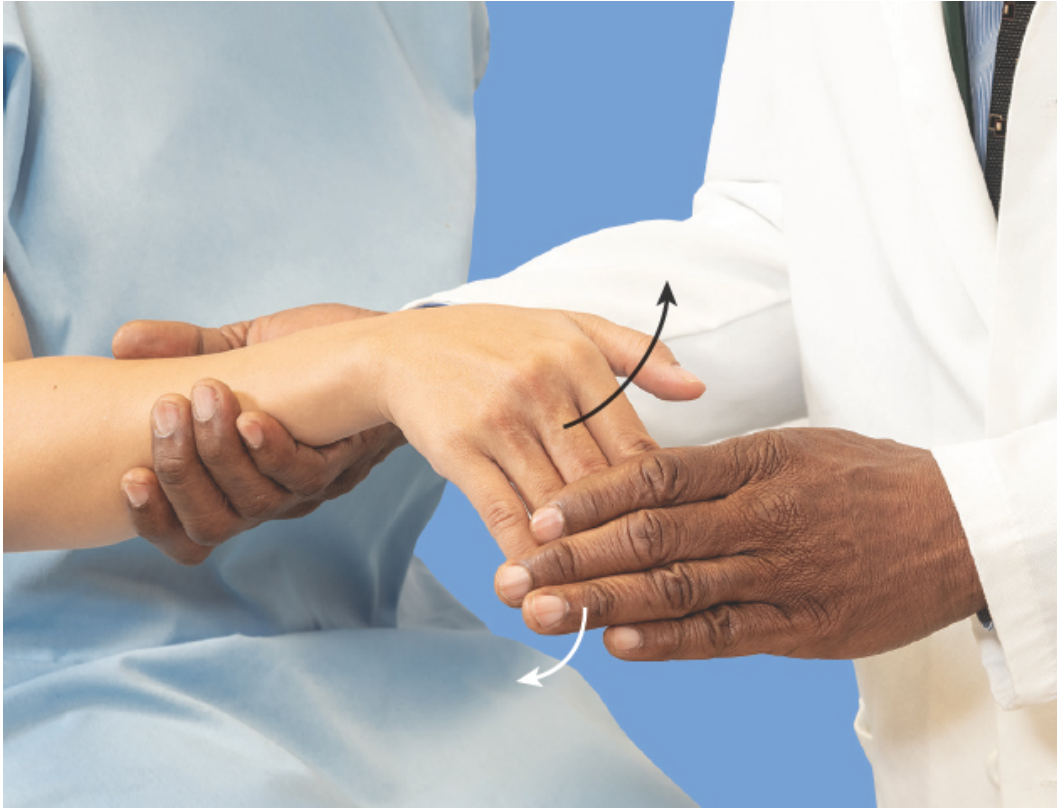

FIGURE 24-27. Testing finger extension (C7, C8, radial nerve—extensor digitorum).

Test finger abduction (C8, T1, ulnar nerve—first dorsal interosseous and abductor digiti minimi). Position the patient's hand with palm down or on its side and with fingers spread. Instruct the patient to prevent you from moving any fingers as you try to force them together ([Fig. 24-28](#)).



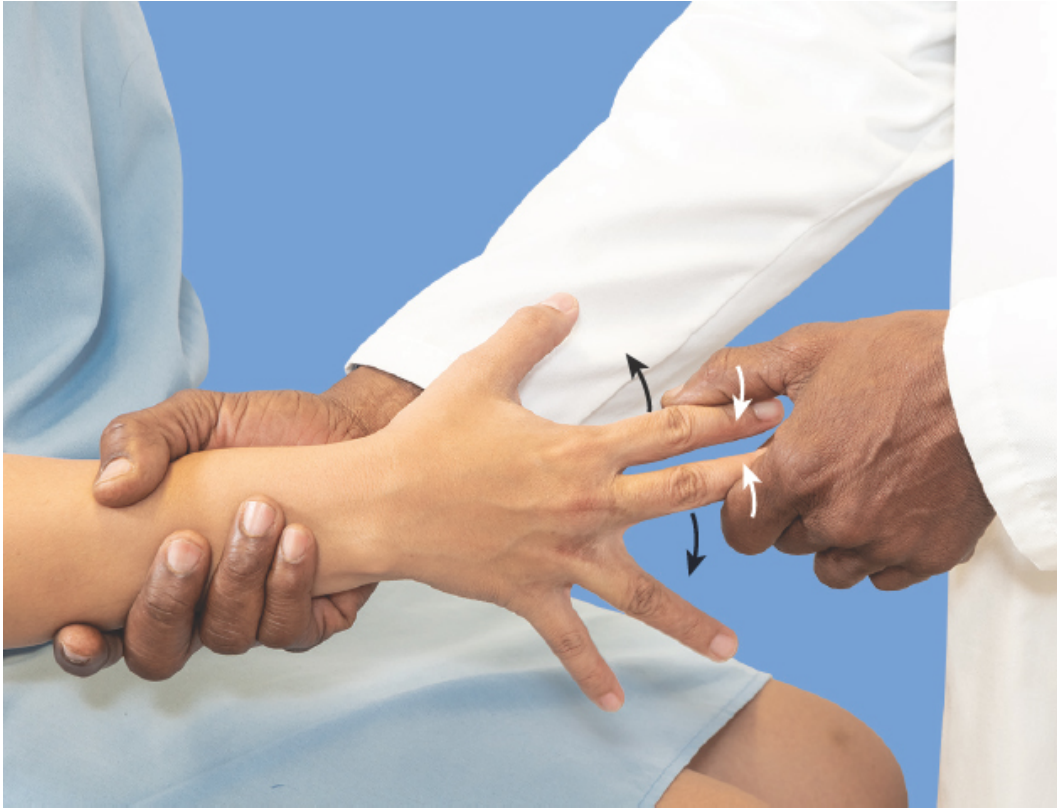

FIGURE 24-28. Testing finger abduction (C8, T1, ulnar nerve—first dorsal interosseous and abductor digiti minimi).

Weak finger abduction occurs in ulnar nerve disorders.

Test abduction of the thumb (C8, T1, median nerve—abductor pollicis brevis). Place the forearm in a fully supinated position. Ask the patient to point the thumb straight upwards toward the ceiling. Try to push the thumb straight down into the palm ([Fig. 24-29](#)).

Inspect for weak abduction of the thumb in median nerve disorders such as carpal tunnel syndrome (see [Chapter 23](#), Musculoskeletal System, p. 782).

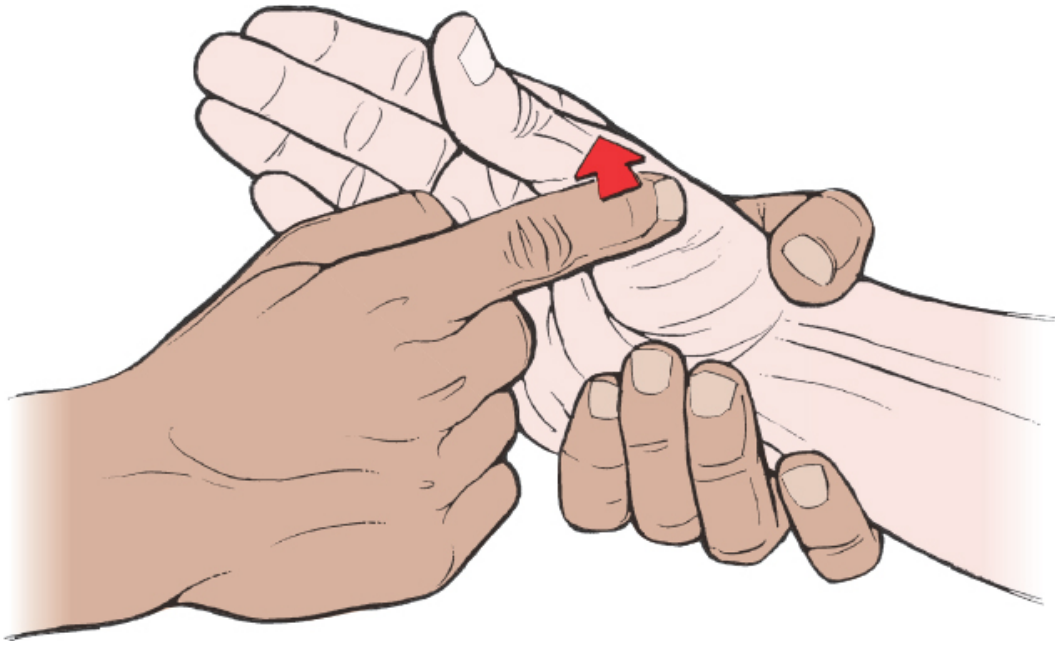

FIGURE 24-29. Testing abduction of the thumb (C8, T1, median nerve—abductor pollicis brevis). (MediClip image copyright (c) 2003 Lippincott Williams & Wilkins. All rights reserved.)

Test flexion at the hip (L2, L3, L4—iliopsoas). With the patient sitting or supine, place your hand on the patient's mid-thigh and asking the patient to raise the leg against your hand (Fig. 24-30).



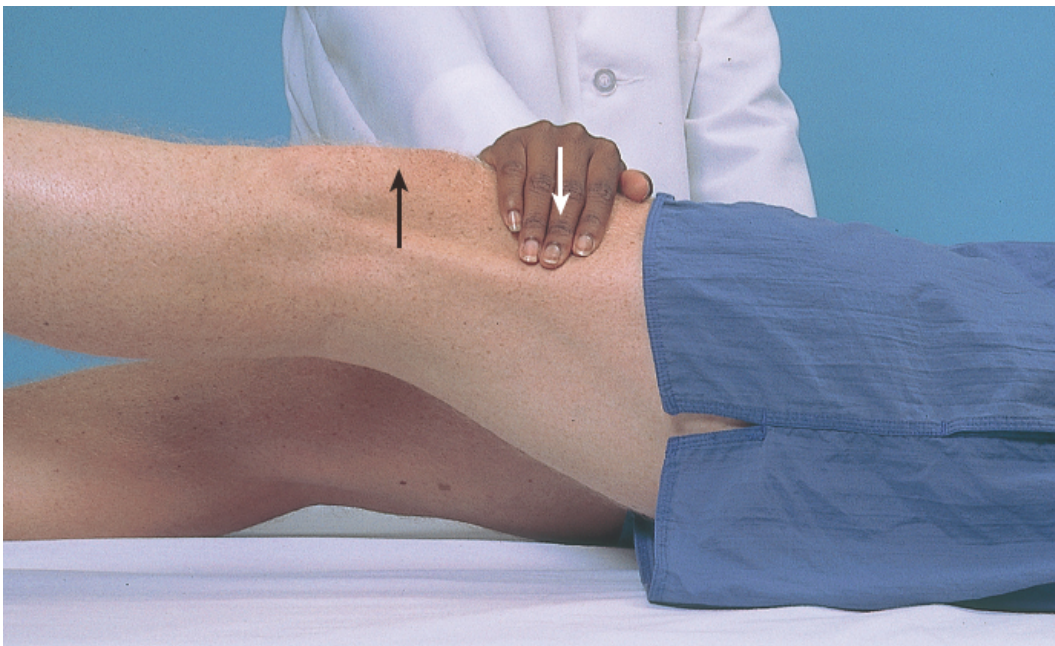

FIGURE 24-30. Testing hip flexion (L2, L3, L4—iliopsoas).

Test adduction at the hips (L2, L3, L4—adductors). Place your hands firmly on the bed between the patient's knees. Ask the patient to bring both legs together.

Symmetric weakness of the proximal muscles suggests myopathy; symmetric weakness of distal muscles suggests polyneuropathy, or disorders of peripheral nerves.

Test abduction at the hips (L4, L5, S1—gluteus medius and minimus). Place your hands firmly outside the patient's knees. Ask the patient to spread both legs against your hands. To test against gravity, have the patient lie on their side and lift their top leg upward.

Test extension at the hips (S1—gluteus maximus). Have the patient lie on the stomach and lift the leg off the bed. Push down on the posterior thigh.

Test extension at the knee (L2, L3, L4—quadriceps). With the patient supine, support the knee in flexion and ask the patient to straighten the leg against your hand ([Fig. 24-31](#)). The quadriceps is one of the strongest muscles in the body, so expect a forceful response. This can also be performed with the patient sitting.



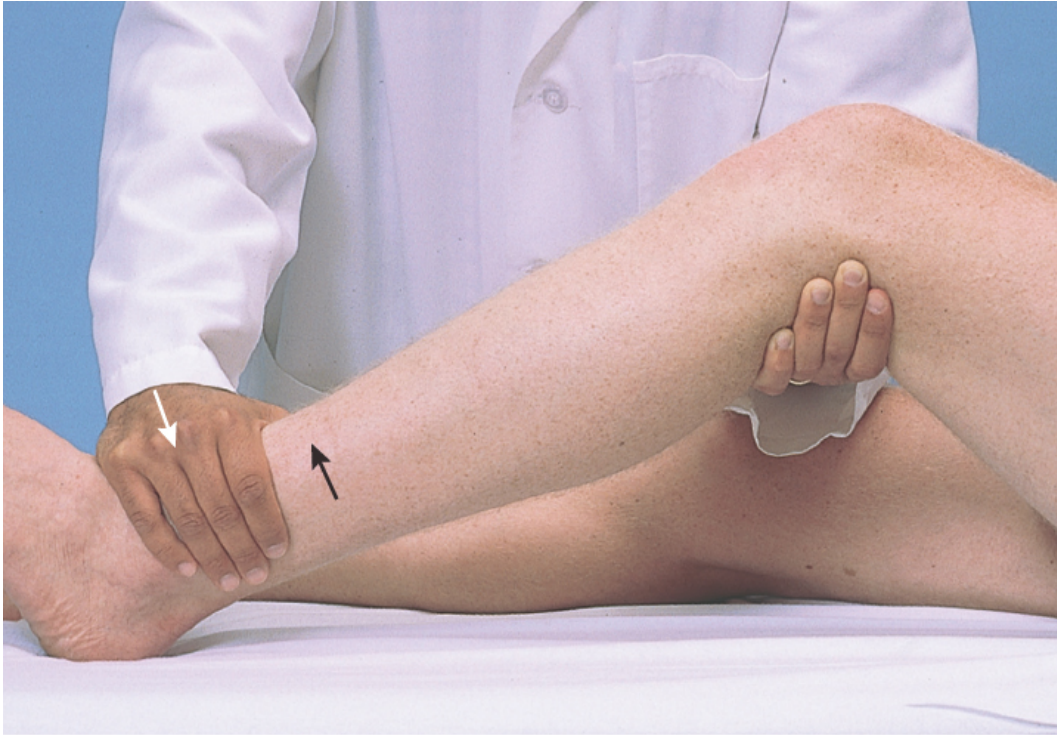

FIGURE 24-31. Testing knee extension (L2, L3, L4—quadriceps).

Test flexion at the knee (L5, S1, S2—hamstrings). With the patient supine, position the patient's leg so that the knee is flexed with the foot resting on the bed. Tell the patient to keep the foot down as you try to straighten the leg (Fig. 24-32).



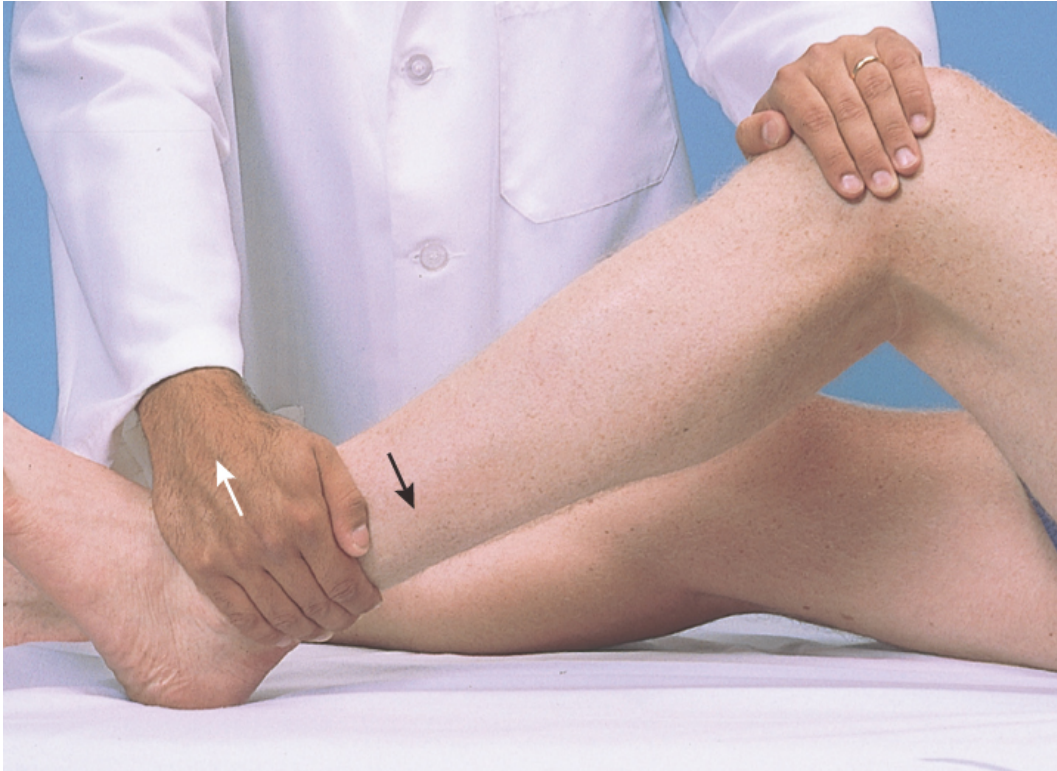

FIGURE 24-32. Testing knee flexion (L5, S1, S2—hamstrings).

Test foot dorsiflexion (L4, L5—tibialis anterior) and *plantarflexion* (S1—gastrocnemius, soleus) at the ankle by asking the patient to pull up (Fig. 24-33) and push down (Fig. 24-34) against your hand. Heel and toe walk also assess foot dorsiflexion and plantar flexion, respectively.



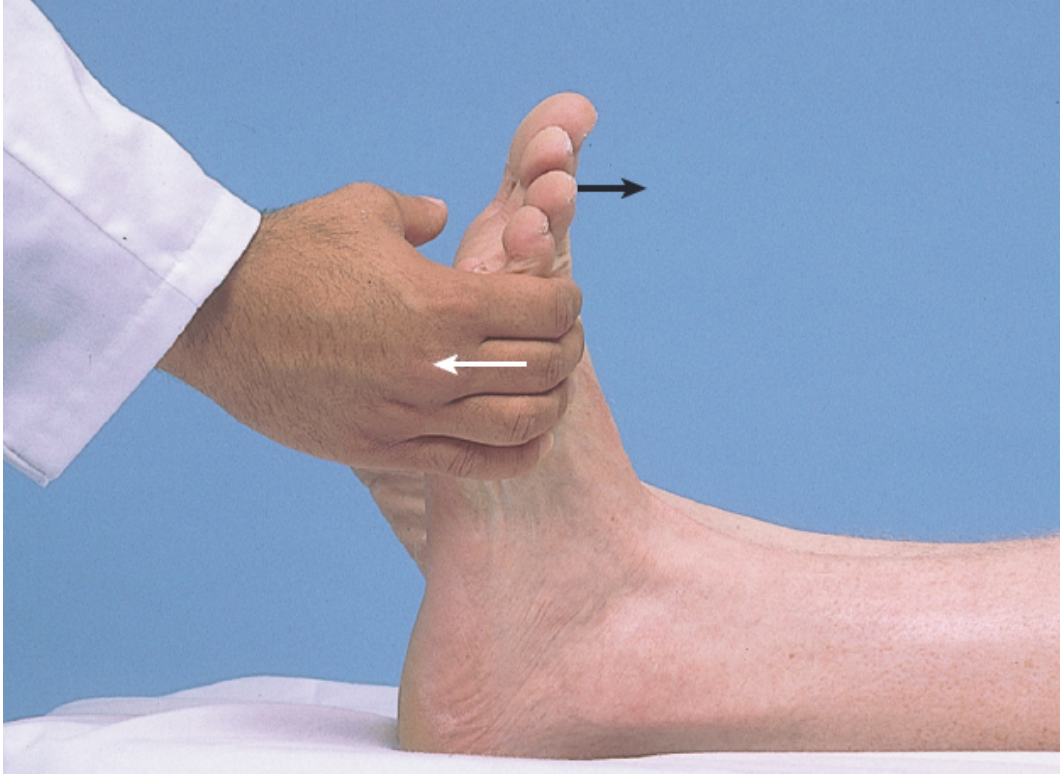

FIGURE 24-33. Testing foot dorsiflexion (L4, L5—tibialis anterior).



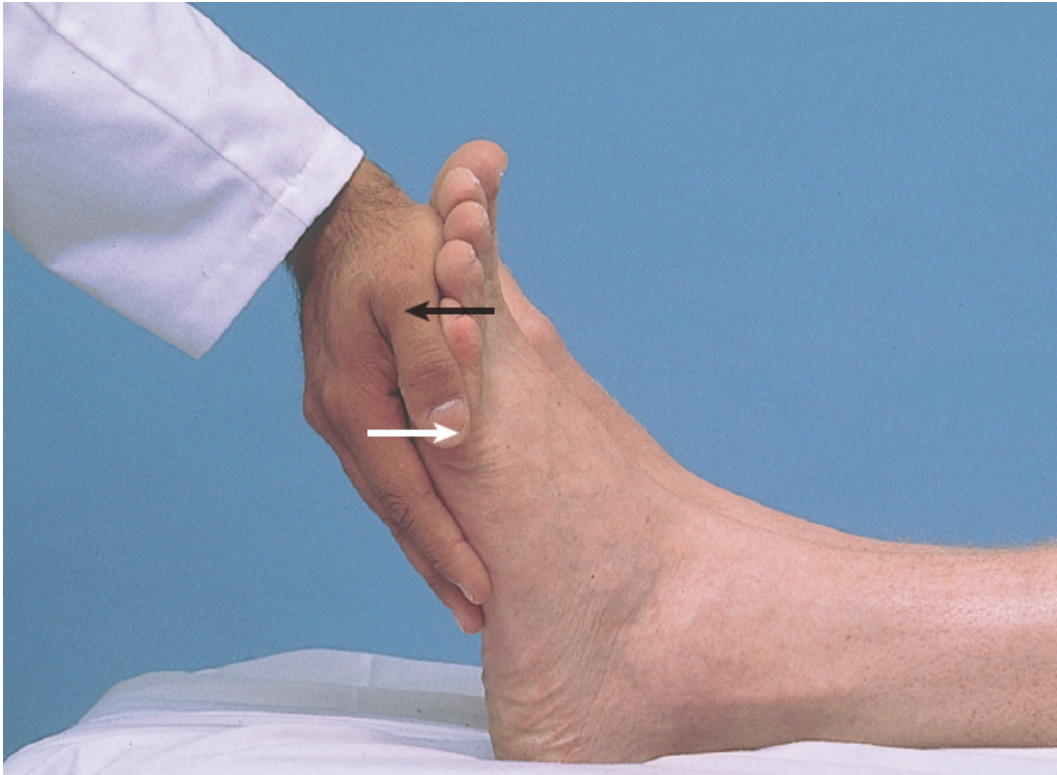

FIGURE 24-34. Testing plantar flexion (S1—gastrocnemius, soleus).

Coordination.

Coordination of muscle movement requires four areas of the nervous system to function in an integrated way:

- Motor system, for muscle strength
- Vestibular system, for balance and for coordinating eye, head, and body movements
- Sensory system, for position sense
- Cerebellar system for integrating the above information to produce normal rhythmic movement and steady posture

In cerebellar disease, look for nystagmus, dysarthria, hypotonia, and ataxia.

Ataxia refers to a loss of control of coordinated voluntary movements.

To assess coordination, observe the patient performing:

- Rapid alternating movements
- Point-to-point movements
- Gait and stance

Rapid Alternating Movements

Arms. Show the patient how to strike one hand on the thigh, raise the hand, turn it over, and then strike the back of the hand down on the same place. Urge the patient to repeat these alternating movements as rapidly as possible ([Fig. 24-35](#)).

Observe the speed, rhythm, and smoothness of the movements. Repeat with the other hand. The nondominant hand may perform less well.



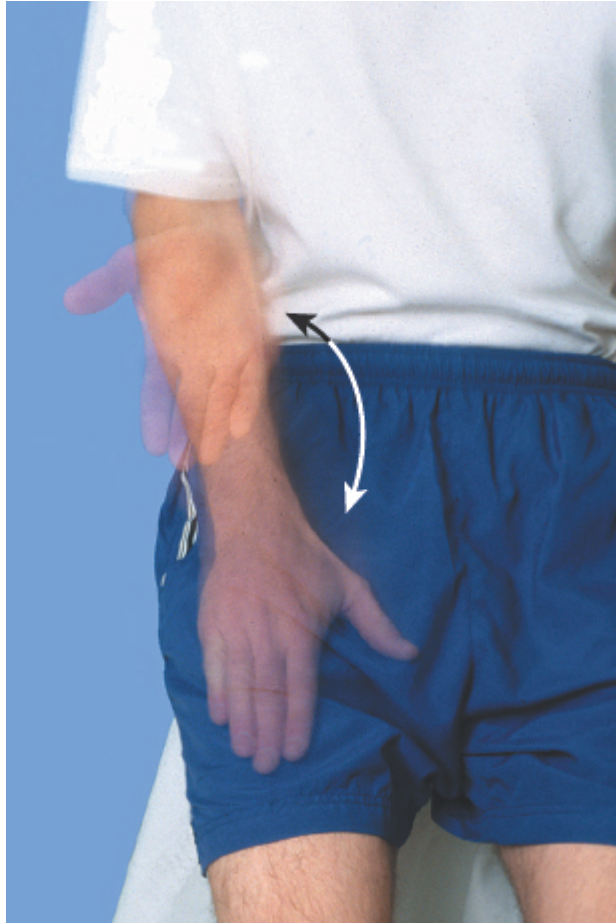

FIGURE 24-35. Testing coordination with rapid alternating arm movement.

In cerebellar disease, instead of alternating quickly, these movements are slow, irregular, and clumsy, an abnormality called **dysdiadochokinesis**.

Show the patient how to tap the distal joint of the thumb with the tip of the index finger, again as rapidly as possible (Fig. 24-36). Again, observe the speed, rhythm, and smoothness of the movements. The nondominant side often performs less well.



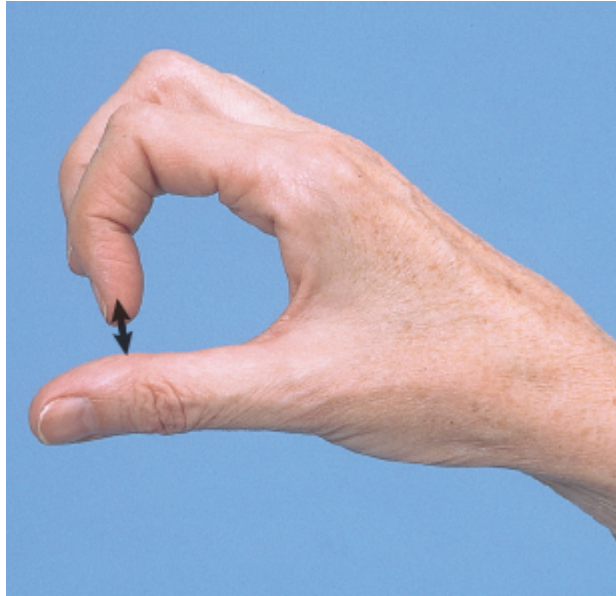

FIGURE 24-36. Testing coordination with rapid finger tapping.

Cerebellar disease causes finger tapping to be imprecise, with an irregular rhythm. Upper motor neuron weakness and basal ganglia disease can also impair these movements, but not in the same manner. Movements will be slow and low amplitude.

Legs. Ask the patient to tap the ball of each foot in turn as quickly as possible on your hand or the floor. Note any slowness or awkwardness. Normally the feet do not perform as well as the hands.

Point-to-Point Movements

Finger-to-Nose Test. Ask the patient to touch your index finger and then his or her nose alternately several times. Move your finger so that the patient has to change directions and extend the arm fully to reach your finger. Observe the accuracy and smoothness of movement and watch for any tremor.

In cerebellar disease, the heel may overshoot the knee (*dysmetria*), then oscillate from side to side down the shin (*intention tremor*). If position sense is absent, the heel lifts too high and the patient tries to look. With eyes closed, performance is poor.

Now hold your finger in one place so that the patient can touch it with one finger with the arm completely outstretched. Ask the patient to alternate between touching his or her nose and touching your finger several times. After several repeats, ask the patient to close both eyes and try several more times. Repeat on the other side. Normally the patient touches the examiner's finger successfully with eyes open or closed. With eyes closed, the patient must rely on position sense and the function of both the labyrinth of the inner ear and the cerebellum to accurately direct movement.

If the accuracy of movement significantly worsens with eyes closed, this indicates a loss of position sense, also called *sensory ataxia*.

Heel-to-Shin Test. With the patient supine, ask the patient to place one heel on the opposite knee, then run it down the shin to the big toe (Fig. 24-37). Observe this movement for smoothness and accuracy. Repetition with the patient's eyes closed tests for position sense. Repeat on the other side.



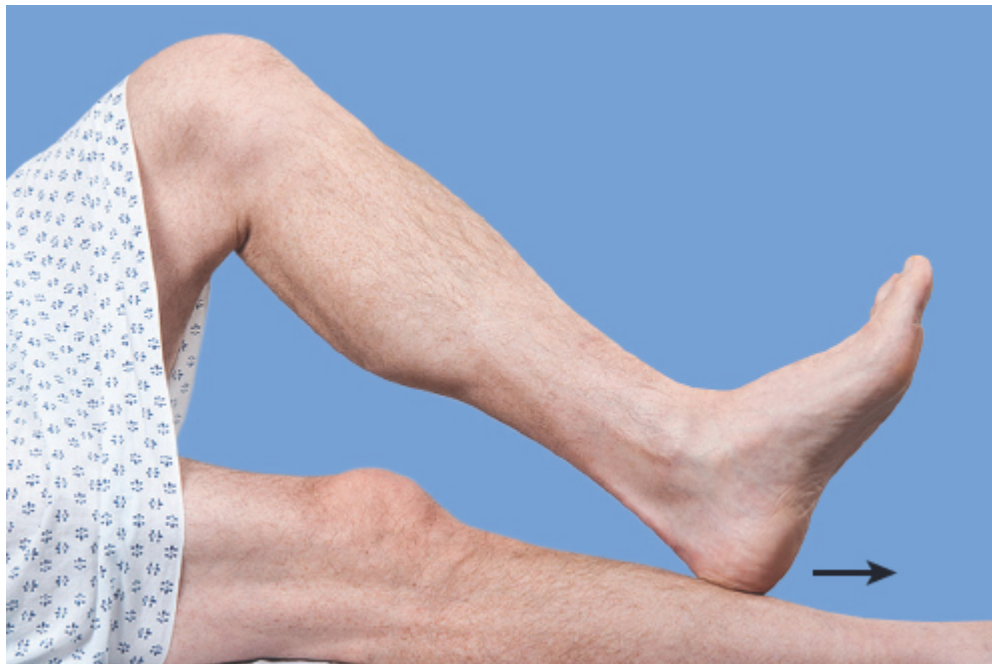

FIGURE 24-37. Testing coordination with heel-to-shin test. (From Weber JR, Kelley JH. *Health Assessment in Nursing*. 6th ed. Wolters Kluwer; 2018, Fig. 25-22.)

In cerebellar disease, movements are clumsy, unsteady, and inappropriately variable in their speed, force, and direction. If the

patient's finger over- or undershoots your finger, this is called **dysmetria**. An intention tremor may appear toward the end of the movement. See [Table 24-8](#), Tremors and Involuntary Movements, pp. 922–923.

Gait. Ask the patient to:

Gait abnormalities increase risk of falls.

- *Rise from a sitting position* without using the arms to push up. (Having the patient cross the arms across the chest will guarantee this.)

Difficulty rising from a chair suggests proximal weakness (extensors of the hip), weakness of the quadriceps (extensor of the knee), or both. See [Box 27-7](#), Timed Get Up and Go Test in [Chapter 27](#), Older Adult, p. 1151.

- *Walk across the room* or down the hall, then turn and come back. Observe posture, stance, balance, swinging of the arms, and movements of the legs. Normally balance is intact, the arms swing symmetrically at the sides, and turns are smooth.

A wide-based, uncoordinated gait with reeling and instability is *ataxic*. Ataxia is seen in cerebellar disease, loss of position sense, and intoxication. Patients with Parkinson disease walk slowly with a stooped posture, shuffling short steps, and minimal arm-swing. See [Table 24-3](#), Abnormalities of Gait and Posture, p. 911.

- *Walk heel-to-toe* in a straight line—called *tandem walking* ([Fig. 24-38](#)).

Tandem walking may reveal ataxia that is not otherwise obvious.

- *Walk on the toes, then on the heels*—these test plantarflexion and dorsiflexion of the ankles as well as balance.

Walking on toes and heels may reveal distal leg weakness. Inability to heel-walk is a sensitive test for corticospinal tract damage.



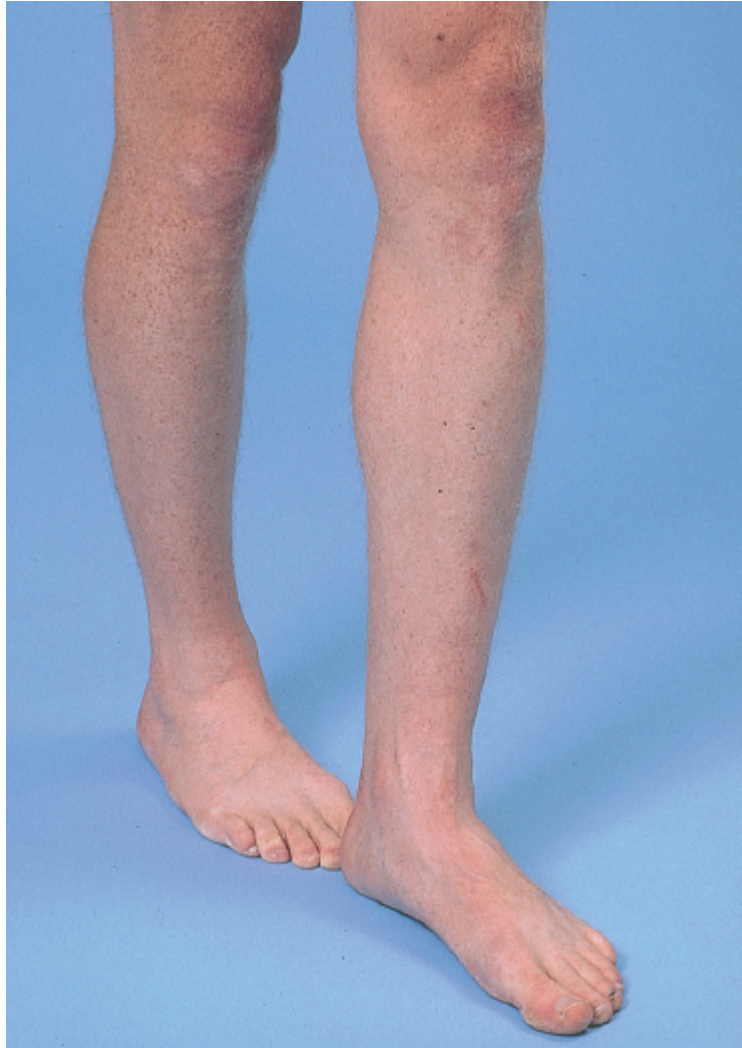

FIGURE 24-38. Testing tandem gait (heel-to-toe).

Romberg Test. This is mainly a test of *position sense*. The patient should first stand with feet together and eyes open and then close both eyes for about 30 seconds without support. Note the patient's ability to maintain an upright posture. Normally any swaying is minimal.

In *sensory ataxia* from loss of position sense, vision compensates for the sensory loss. The patient stands fairly well with eyes open but loses balance when they are closed, a positive Romberg sign. In *cerebellar ataxia*, the patient has difficulty standing with feet together whether the eyes are open or closed.

Sensory System

To evaluate the sensory system, you will test several kinds of sensation:

- Pain and temperature (spinothalamic tracts)
- Position and vibration (posterior columns)
- Light touch (both of these pathways)
- Discriminative sensations, which rely on some of the above sensations but also involve processing by the sensory cortex

Assess the patient carefully to establish the pattern of any sensory loss, which can help determine whether the underlying lesion is central or peripheral. Is the sensory loss bilateral or unilateral? Is it symmetric? Which modalities are involved? The pattern you find may suggest a dermatomal distribution, a polyneuropathy, or a spinal cord syndrome.

See Table 24-1, Disorders of the Central and Peripheral Nervous Systems, pp. 907–909.

Correlate any abnormal findings with motor and reflex activity to establish the location of the causative lesion. Accurate physical diagnosis of the many conditions with impaired sensation requires time and practice.

Certain spinal cord syndromes produce crossed sensory findings, both ipsilateral and contralateral to the spinal cord injury. Refer to specialty textbooks for further discussion.

Patterns of Testing.

Because sensory testing is tiring for many patients and can produce unreliable results, conduct the examination as efficiently as possible. You need not test all modalities in all patients. Focus on areas that have numbness or pain, motor or reflex abnormalities suggesting a lesion of the spinal cord or PNS, and trophic changes such as absent or excessive sweating, atrophic skin, or cutaneous ulceration.

Meticulous sensory mapping helps establish the level of a spinal cord lesion, or if a peripheral lesion is localized to a nerve root, a

major peripheral nerve, or one of its branches. You may need to retest at another time to confirm abnormalities.

The following patterns of testing help you to identify sensory deficits accurately and efficiently ([Box 24-8](#)).

Box 24-8. Tips for Detecting Sensory Deficits

- *Compare symmetric areas* on the two sides of the body, including the arms, legs, and trunk.
- *Vary the pace of your testing* so that the patient does not merely respond to your repetitive rhythm.
- When you detect an area of sensory loss or hypersensitivity, *map out its boundaries* in detail. Stimulate first at a point of reduced sensation, then in progressive steps until the patient reports a change to normal sensation.



- For *pain, temperature, and touch* sensation, *compare distal to proximal areas* of the extremities. Scatter the stimuli to sample most of the dermatomes and major peripheral nerves (see [Figs. 24-42 to 24-45](#)). One suggested pattern is to include:
 - both shoulders (C5)
 - inner and outer aspects of the forearms (C6 and T1)
 - thumbs and little fingers (C6 and C8)
 - fronts of both thighs (L3)
 - ankle at the medial malleolus (L4)
 - dorsum of the foot (L5)
 - fifth toes (S1)
 - medial aspect of each buttock (S3)
- For *vibration and position* sensation, test the fingers and toes first. If these are normal, you may safely assume that more proximal areas are also be normal.

A hemisensory loss pattern suggests a lesion in the contralateral cerebral hemisphere; a sensory level (when one or more sensory modalities are reduced below a dermatome on one or both sides) suggests a spinal cord lesion.

Here, all sensation in the hand is lost. Testing in a progressively more proximal direction reveals a gradual return to normal sensation at the wrist. This pattern does not fit either a peripheral nerve or dermatomal distribution (see pp. 880–885). If bilateral, it suggests the “glove” of the “stocking-glove” sensory loss of polyneuropathy, often seen in diabetes.

Symmetric distal sensory loss suggests a *polyneuropathy*. You may miss this finding unless you compare distal and proximal sensation.

Before each of the following tests, show the patient what you plan to do and explain how you would like the patient to respond. The patient’s eyes should be closed during actual testing.

Pain.

Use the stick portion of a broken cotton swab, or other suitable tool. Occasionally, substitute the blunt end for the point. Ask the patient, “Is this sharp or dull?” or, when making comparisons, “Does this feel the same as this?” Apply the lightest pressure needed for the stimulus to feel sharp; avoid heavy pricks that draw blood. **To prevent transmitting any infection, safely discard the device after use. Do not reuse it on another person.**

Analgesia refers to absence of pain sensation, *hypalgesia* refers to decreased sensitivity to pain, and *hyperalgesia* refers to increased pain sensitivity.

Temperature.

Testing skin temperature is often omitted if pain sensation is normal. If there are sensory deficits, use a tuning fork warmed or cooled by running water. Touch the skin and ask the patient to identify “hot” or “cold.”

Light Touch.

With a fine wisp of cotton, touch the skin lightly, avoiding pressure. Ask the patient to respond whenever a touch is felt, and to compare one area with another. Avoid testing calloused skin, which is normally relatively insensitive.

Anesthesia is absence of touch sensation, *hypesthesia* is decreased sensitivity to touch, and *hyperesthesia* is increased sensitivity.

Vibration.

Use a relatively low-pitched tuning fork of 128 Hz. Tap the prongs on the heel of your hand and place the base firmly over a distal interphalangeal joint of the patient's finger, then over the interphalangeal joint of the big toe (Fig. 24-39). Ask what the patient feels. If you are not sure whether the patient is feeling pressure or vibration, ask the patient to tell you when the vibration stops. Then touch the tuning fork to stop it from vibrating and confirm this change with the patient. If vibration sense is impaired, proceed to more proximal bony prominences (e.g., wrist, elbow; medial malleolus, shin, patella, anterior superior iliac spine, spinous processes, clavicles).



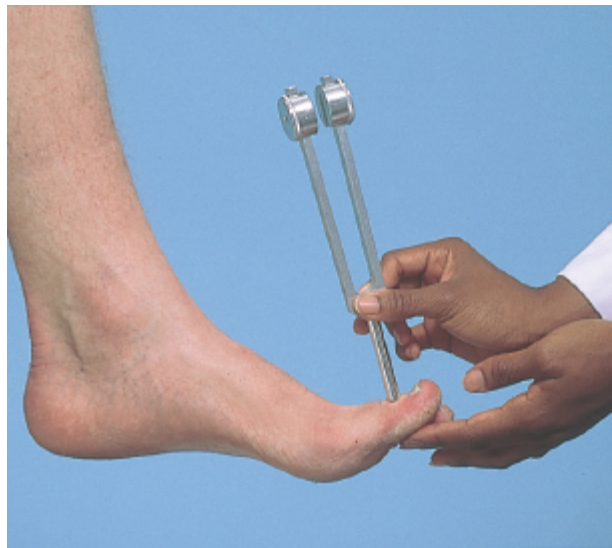

FIGURE 24-39. Testing vibration sense.

Vibration sense is often the first sensation lost in a peripheral neuropathy and increases the likelihood of peripheral neuropathy 16-fold.⁶ Causes include diabetes, alcoholism, and certain

medications. Posterior column disease, seen in tertiary syphilis or vitamin B₁₂ deficiency, also causes loss of vibration sense.⁷¹

Testing vibration sense in the trunk is useful when identifying the level of a cord lesion.

Proprioception (Joint Position Sense).

Grasp the patient's big toe, *holding it by its sides* between your thumb and index finger, then pull it away from the other toes (Fig. 24-40). This prevents extraneous tactile stimuli from affecting testing. Demonstrate “up” and “down” as you move the patient's toe clearly upward and downward. Then, with the patient's eyes closed, ask the patient to say “up” or “down” when moving the large toe in a small arc.



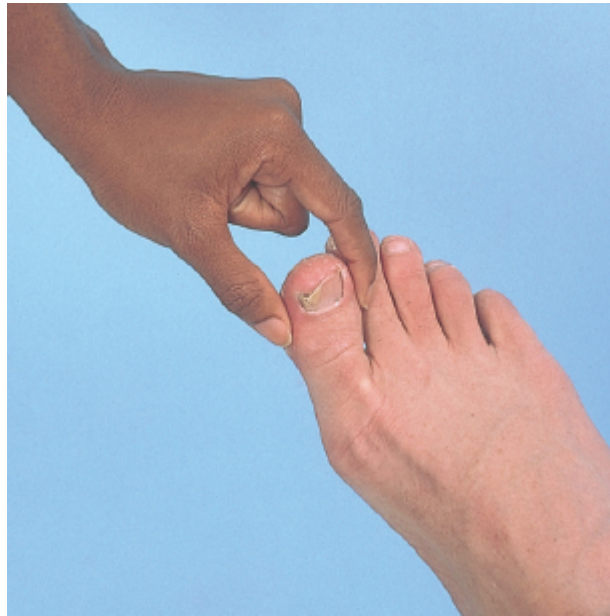

FIGURE 24-40. Testing joint position sense (proprioception).

Loss of position sense, like loss of vibration sense, is seen in tertiary syphilis, multiple sclerosis, or B₁₂ deficiency from posterior column damage, and in diabetic neuropathy.

Move the toe several times on each side. If position sense is impaired, move proximally to test the ankle joint. In a similar fashion, test position in the

fingers, moving proximally, if indicated, to the metacarpophalangeal joints, wrist, and elbow.

Discriminative Sensations.

Several additional techniques test the ability of the sensory cortex to correlate, analyze, and interpret sensations. Because discriminative sensations depend on touch and position sense, they are useful only when these sensations are either intact or only slightly impaired.

If touch and position sense are normal, decreased or absent, discriminative sensation indicates a lesion in the sensory cortex. Stereognosis, number identification, and two-point discrimination are also impaired in posterior column disease.

Screen a patient with *stereognosis*, and proceed to other methods, if indicated. The patient's eyes should be closed during all these tests.

- *Stereognosis*. Stereognosis refers to the ability to identify an object by feeling it. Place a familiar object such as a coin, paper clip, key, pencil, or cotton ball, in the patient's hand and ask the patient to tell you what it is. Normally a patient will manipulate it skillfully and identify it correctly within 5 seconds. Asking the patient to distinguish "heads" from "tails" on a coin is a sensitive test of stereognosis.

Astereognosis refers to the inability to recognize objects placed in the hand.

- *Number identification (graphesthesia)*. If arthritis or other conditions prevent the patient from manipulating an object well enough to identify it, test the ability to identify numbers. With the blunt end of a pen or pencil, draw a large number in the patient's palm (Fig. 24-41). Normally, a person can identify most such numbers.



FIGURE 24-41. Testing discriminative sensation using number identification (graphesthesia).

The inability to recognize numbers, or *graphesthesia*, indicates a lesion in the sensory cortex.

- *Point localization.* Briefly touch a point on the patient's skin. Then ask the patient to open both eyes and point to the place touched. Normally a person can do so accurately.

Lesions of the sensory cortex impair the ability to localize points accurately.

- *Extinction.* Touch each arm individually, then simultaneously touch corresponding areas on both arms. Ask where the patient feels your touch

with each stimulus. Normally both stimuli are felt. The face and legs can also be tested in the same manner.

In sensory neglect, stimuli on one side of the body are ignored despite intact primary sensory modalities. With extinction to double simultaneous stimulation, patients will correctly identify a tactile stimulus if the affected side is touched individually but will report touch only on the unaffected side if both sides are touched simultaneously.

Lesions in the cerebral hemisphere cause extinction of the contralateral side, especially lesions in the right parietal lobe or right basal ganglia.

Dermatomes.

A *dermatome* is the band of skin innervated by the sensory root of a single spinal nerve. Knowledge of dermatomes helps you localize neurologic lesions to a specific level of the spinal cord, particularly in spinal cord injury. Dermatome and peripheral nerve patterns are illustrated in Figures 24-42 to 24-45, which reflect the international standard recommended by the American Spinal Injury Association.⁷² Dermatome levels are more variable between individuals than these diagrams suggest. They overlap at their upper and lower margins and also slightly across the midline. Do not try to memorize all the dermatomes. Instead, focus on learning the dermatomes shaded in green.

In spinal cord injury, all dermatomes below the level of injury can be affected. The sensory level may be several segments *lower* than the spinal lesion, for reasons that are not well understood.

Percussing for the level of vertebral pain may be helpful. In radiculopathy, damage to a spinal nerve root causes sensory loss limited to that dermatome.

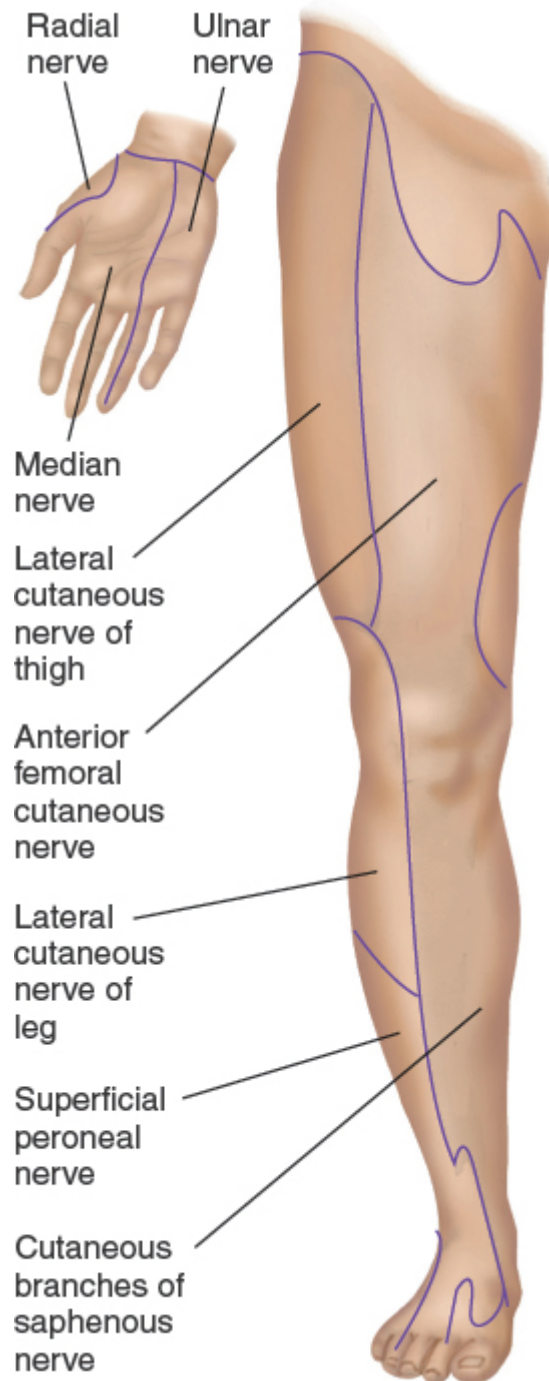

FIGURE 24-42. Areas innervated by peripheral nerves (anterior surface of right lower extremity).



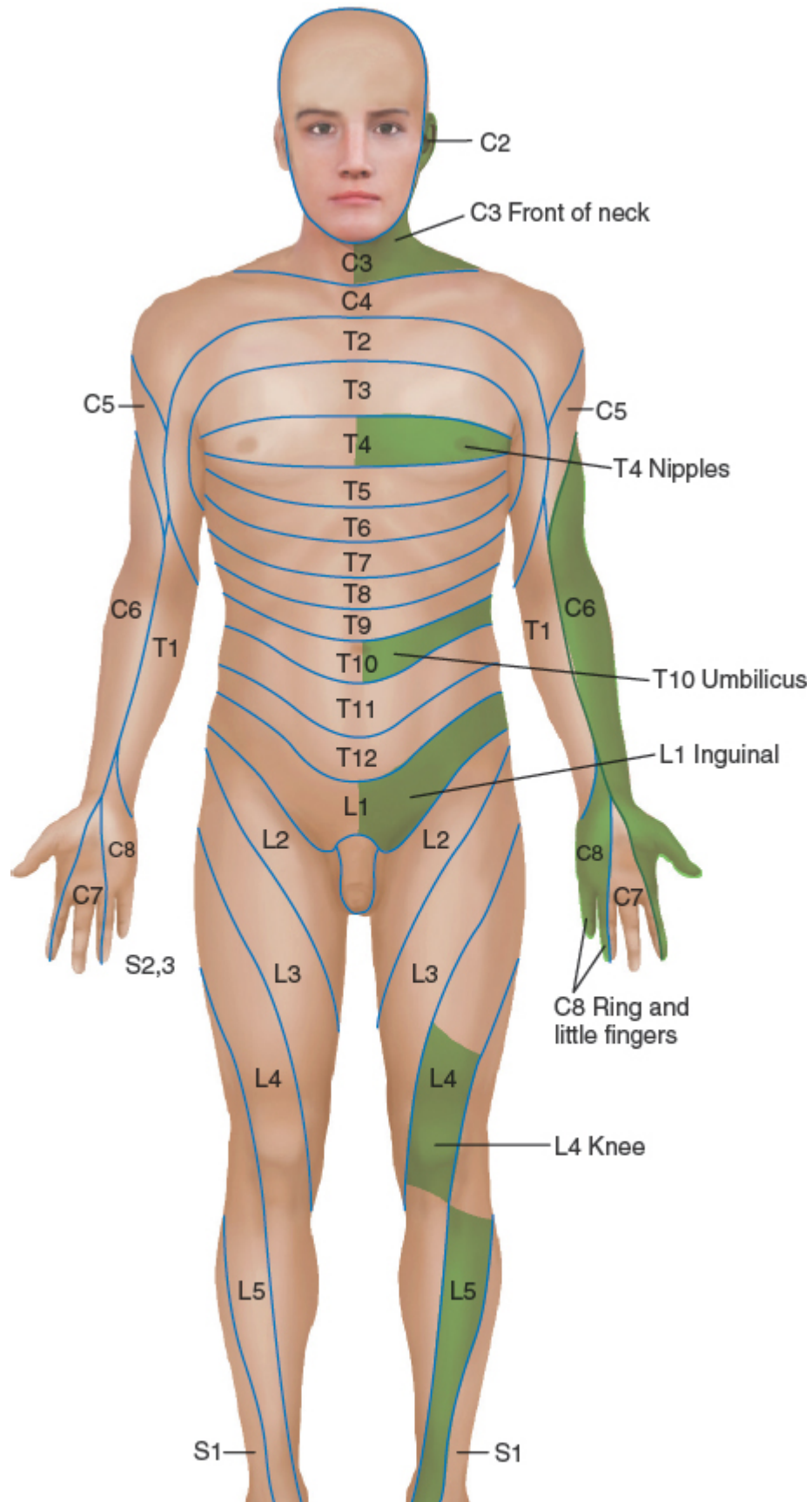

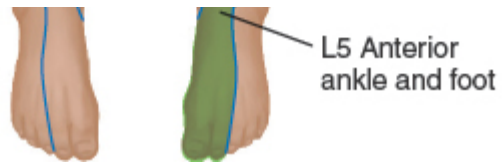

FIGURE 24-43. Dermatomes innervated by posterior roots.

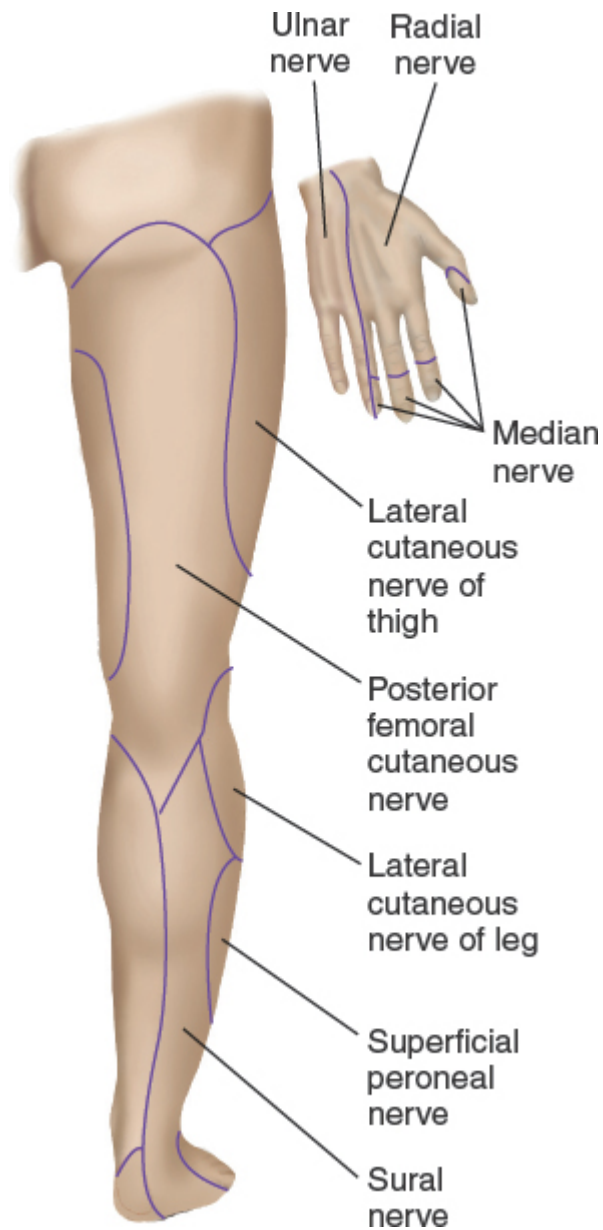

FIGURE 24-44. Areas innervated by peripheral nerves (posterior surface of right lower extremity).



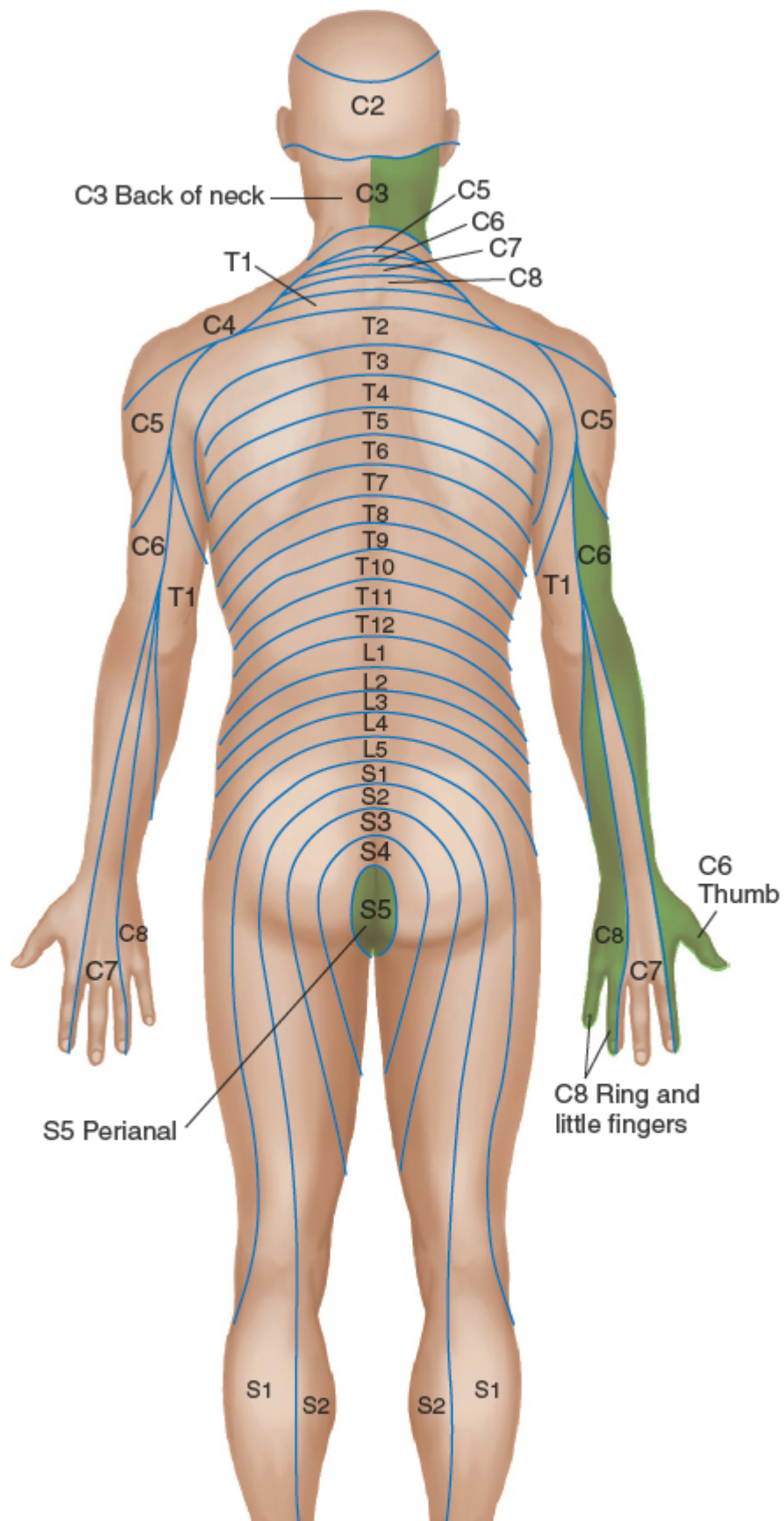

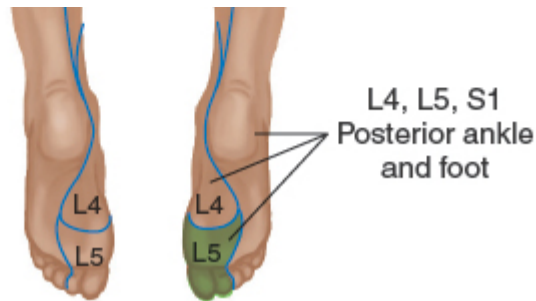

FIGURE 24-45. Dermatomes innervated by posterior roots.

Muscle Stretch Reflexes

Eliciting the *muscle stretch reflexes* requires special handling of the reflex hammer. Select a properly weighted reflex hammer and learn the different uses of the pointed end and the flat end. For example, the pointed end is useful for striking small areas, such as your finger as it overlies the biceps tendon.

Test the reflexes as follows:

- Encourage the patient to relax, then position the limbs properly and symmetrically.

Hold the reflex hammer *loosely* between your thumb and index finger so that it swings freely in an arc within the limits set by your palm and other fingers (Fig. 24-46).

- With your wrist relaxed, strike the tendon briskly using a rapid wrist movement. Allow the hammer to do the work. Your strike should be *quick and direct*, not glancing.

Note the speed, force, and amplitude of the reflex response and grade the response using the scale in [Box 24-9](#). Always compare the response of one side with the other. Reflexes are usually graded on a 0 to 4 scale.⁷³

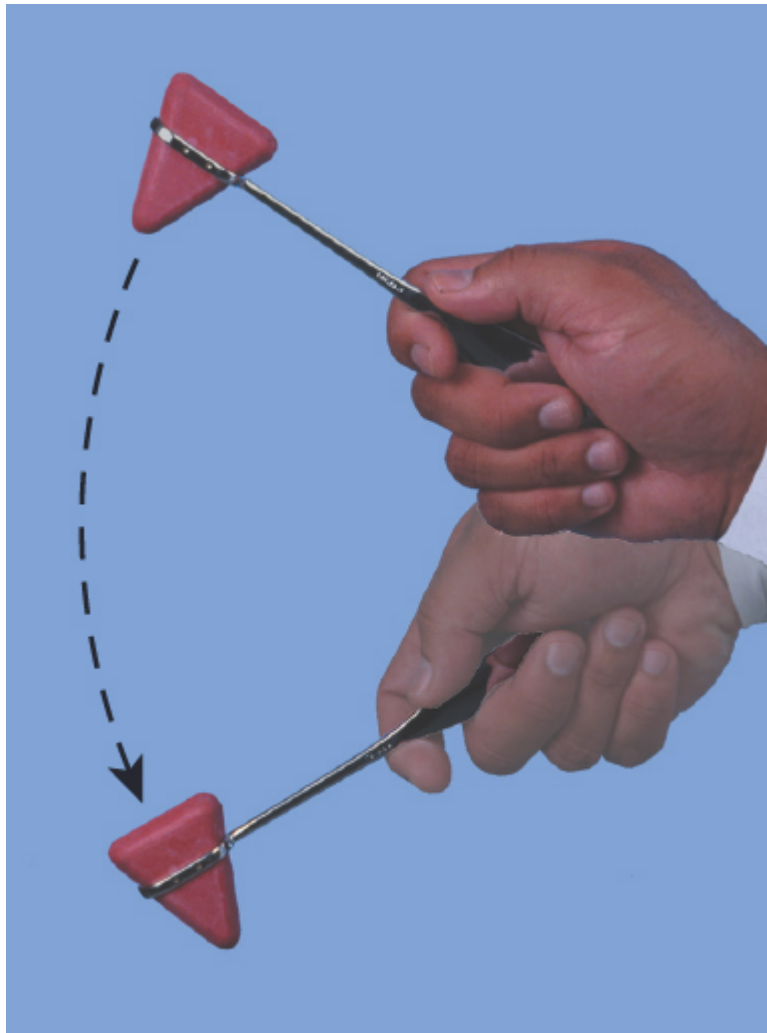

FIGURE 24-46. Proper use of a reflex hammer: Striking with a brisk relaxed swing.

Box 24-9. Scale for Grading Reflexes

- 4 Very brisk, with *clonus* (rhythmic oscillations between flexion and extension)
- 3 Brisker than average; possibly but not necessarily indicative of disease
- 2 Average; normal
- 1 Somewhat diminished, or requires reinforcement
- 0 Reflex absent

Hyperactive reflexes (hyperreflexia) occur in CNS lesions affecting the descending corticospinal tract. Look for associated upper motor neuron findings of weakness, spasticity, and/or a positive Babinski sign.

Hypoactive or absent reflexes (hyporeflexia) occur in PNS lesions affecting the spinal nerve roots, brachial or lumbosacral plexus, or peripheral nerves. Look for associated lower motor neuron findings of weakness, atrophy, and/or fasciculations.

Reflex response depends partly on the force of your strike on the tendon. Only use enough force to provoke a definite response. Symmetrically increased, diminished, or even absent reflexes can be normal. Differences between sides are more definitive for disease and are usually easier to detect than symmetric changes on both sides.

If a reflex seems diminished or absent, use *reinforcement*, a technique involving isometric contraction of other muscles for up to 10 seconds that may increase reflex activity. If reinforcement is required to obtain a reflex, grade the response a “1.” To reinforce the arm reflexes, ask the patient to clench the teeth or to squeeze both knees together. If leg reflexes are diminished or absent, ask the patient to lock fingers and pull one hand against the other. Tell the patient to pull just before you strike the patellar or Achilles tendon (Fig. 24-47).

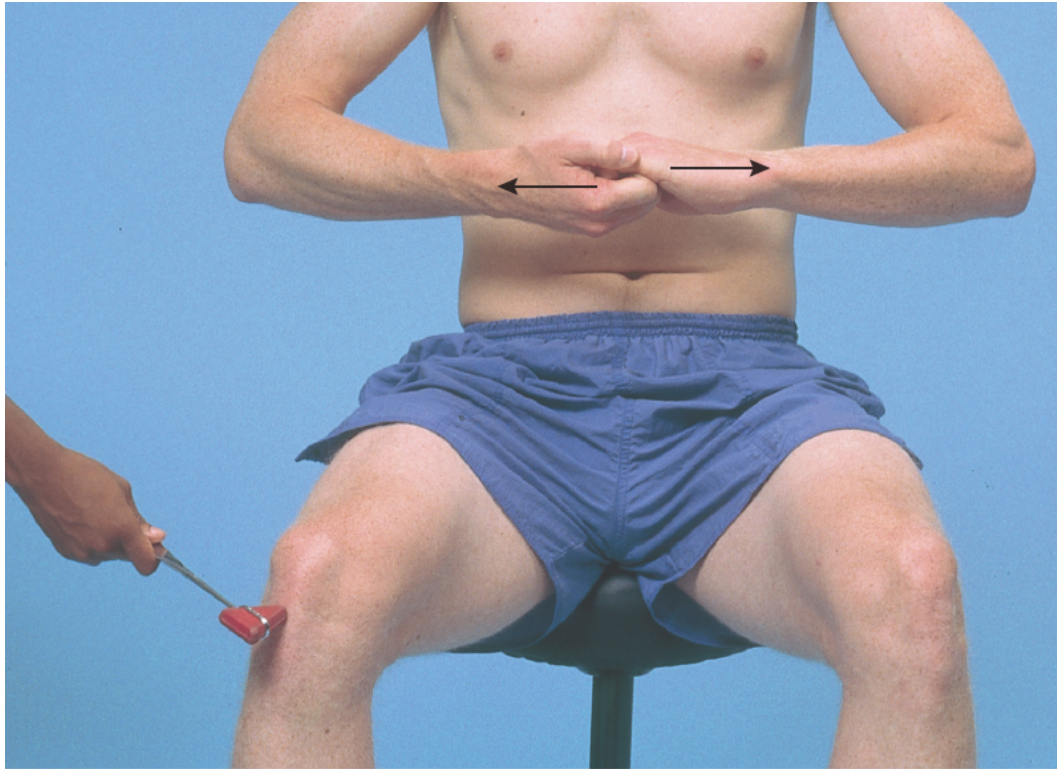

FIGURE 24-47. Reinforcing the quadriceps (patellar) reflex.

Biceps Reflex (C5, C6).

The patient's elbow should be partially flexed, and the forearm pronated with palm down. Place your thumb or finger firmly on the biceps tendon. Aim the strike with the reflex hammer directly through your digit toward the biceps tendon ([Figs. 24-48](#) and [24-49](#)).

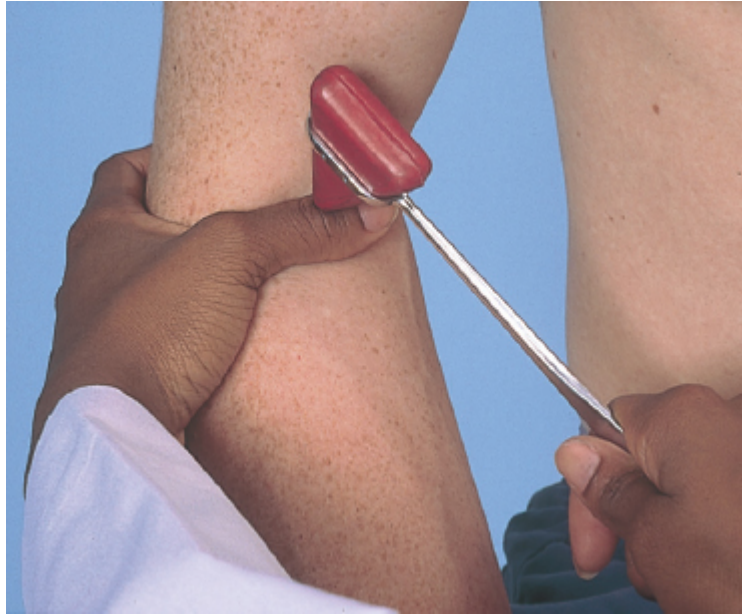

FIGURE 24-48. Biceps reflex (C5, C6)—patient sitting.



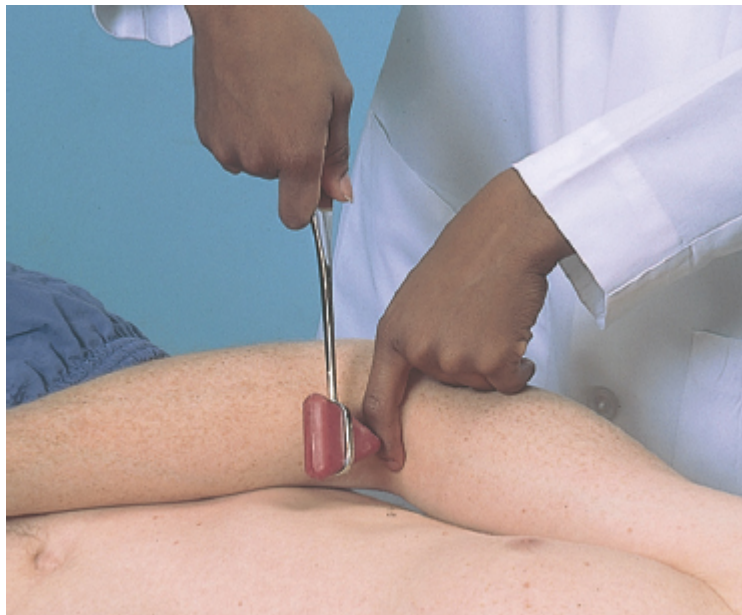

FIGURE 24-49. Biceps reflex (C5, C6)—patient supine.

Observe flexion at the elbow and watch for and feel the contraction of the biceps muscle.

Triceps Reflex (C6, C7).

The patient may be sitting or supine. Flex the patient's arm at the elbow, with palm toward the body, and pull it slightly across the chest. Strike the triceps

tendon with a direct blow directly behind and just above the elbow (Figs. 24-50 and 24-51). Watch for contraction of the triceps muscle and extension at the elbow.



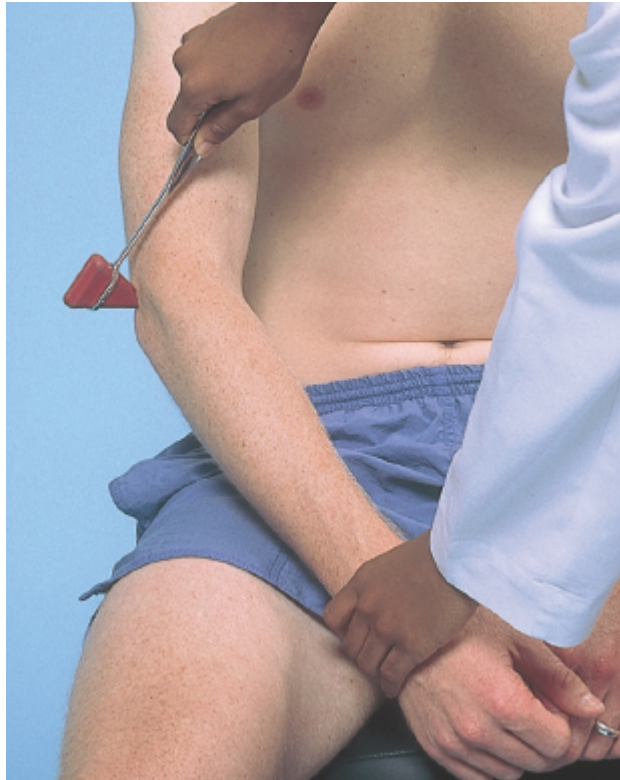

FIGURE 24-50. Triceps reflex (C6, C7)—patient sitting.



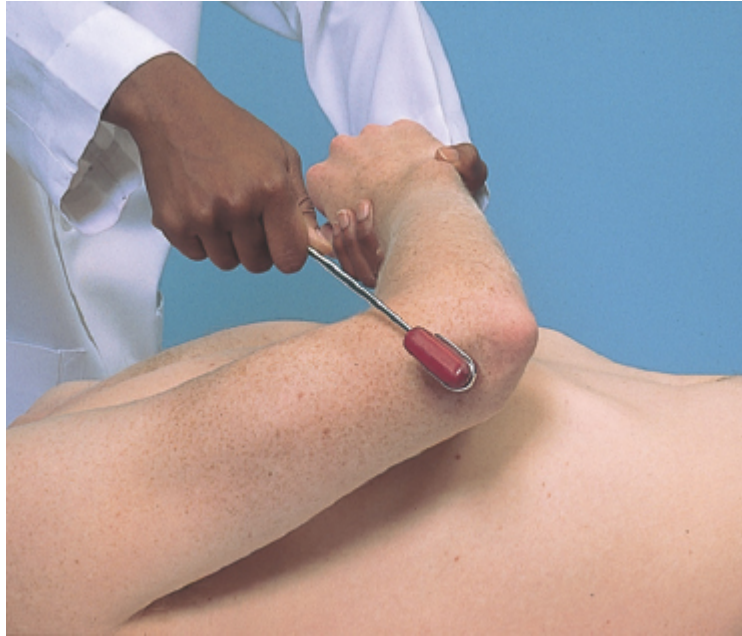

FIGURE 24-51. Triceps reflex (C6, C7)—patient supine.

If you have difficulty getting the patient to relax, try supporting the upper arm. Ask the patient to let the arm go limp, as if it were “hung up to dry.” Then strike the triceps tendon ([Fig. 24-52](#)).



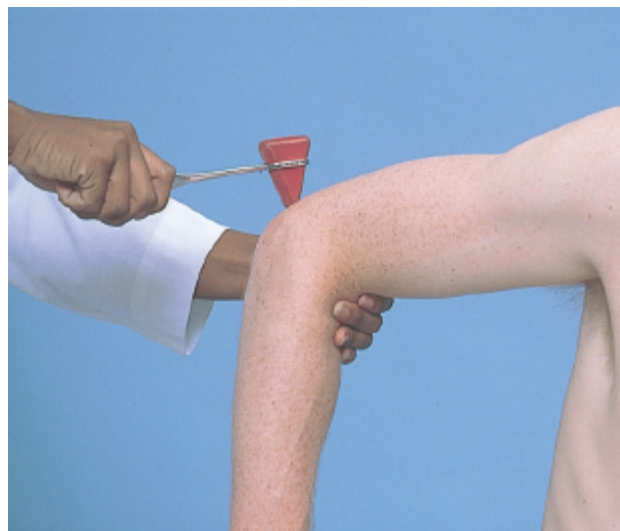

FIGURE 24-52. Triceps reflex (C6, C7)—patient sitting, and elbow supported.

Brachioradialis Reflex (C5, C6).

The patient's hand should rest on the abdomen or the lap, with the forearm partly pronated. Strike the radius with the point or flat edge of the reflex hammer, about 2 to 4 inches above the wrist (Fig. 24-53). Watch for flexion at the elbow and supination of the forearm.



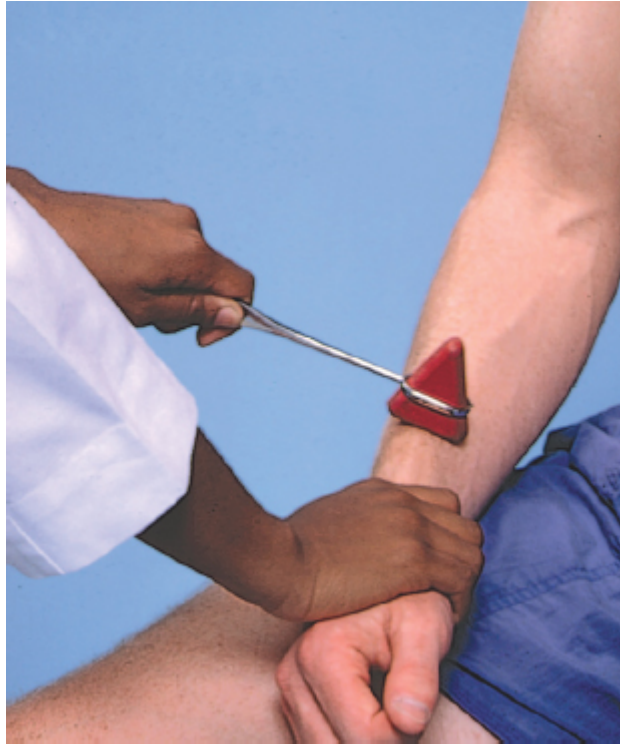

FIGURE 24-53. Brachioradialis reflex (C5, C6).

Quadriceps (Patellar) Reflex (L2, L3, L4).

The patient may be either sitting or lying down as long as the knee is flexed. Briskly tap the patellar tendon just below the patella (Fig. 24-54). Note contraction of the quadriceps with extension at the knee. Placing your hand on the patient's anterior thigh lets you feel this reflex.



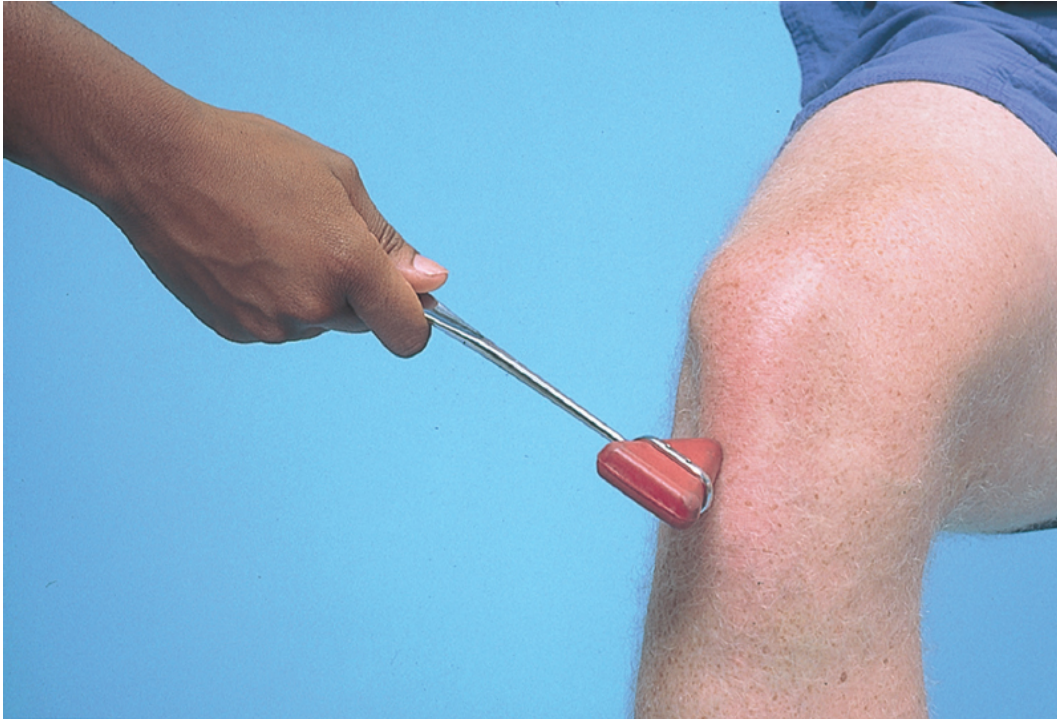

FIGURE 24-54. Quadriceps/patellar (L2, L3, L4) reflex—patient sitting.

There are two options for examining the supine patient. Supporting both knees at once allows you to assess small differences between quadriceps reflexes by repeatedly testing one reflex and then the other (Fig. 24-55). If supporting both legs is uncomfortable for you or the patient, you can place your supporting arm under the patient's leg (Fig. 24-56). Some patients find it easier to relax with this method.



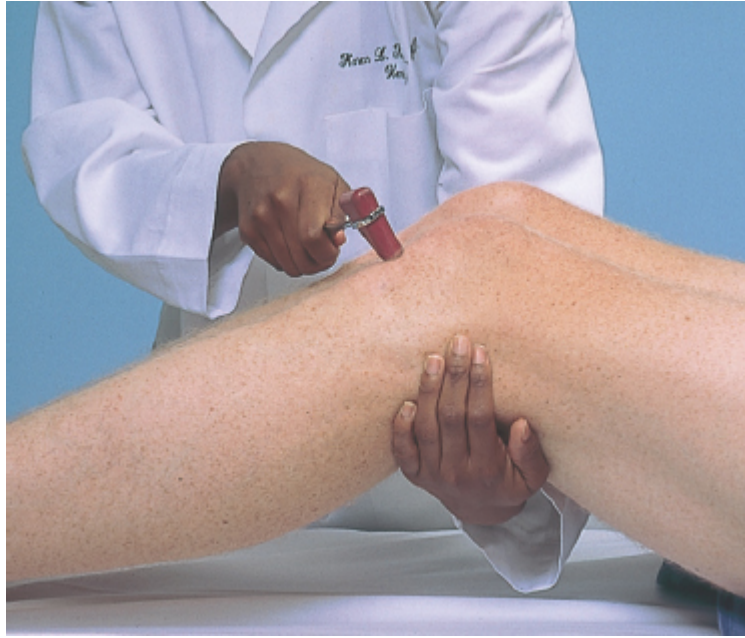

FIGURE 24-55. Quadriceps/patellar (L2, L3, L4) reflex—patient supine with both legs supported.



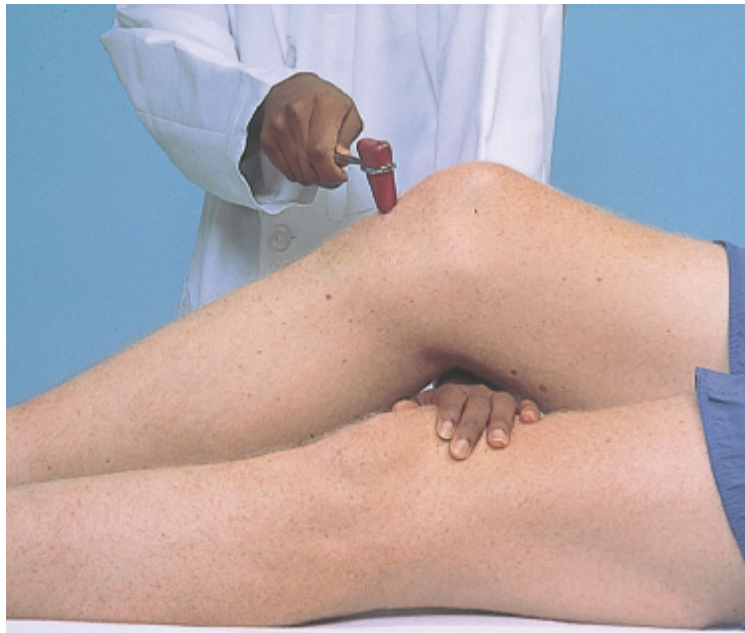

FIGURE 24-56. Quadriceps/patellar (L2, L3, L4) reflex—patient supine with one leg supported.

Achilles (Ankle) Reflex (Primarily S1).

If the patient is sitting, partially dorsiflex the foot at the ankle. Persuade the patient to relax. Strike the Achilles tendon, and watch and feel for plantar

flexion at the ankle (Fig. 24-57). Also note the speed of relaxation after muscular contraction.



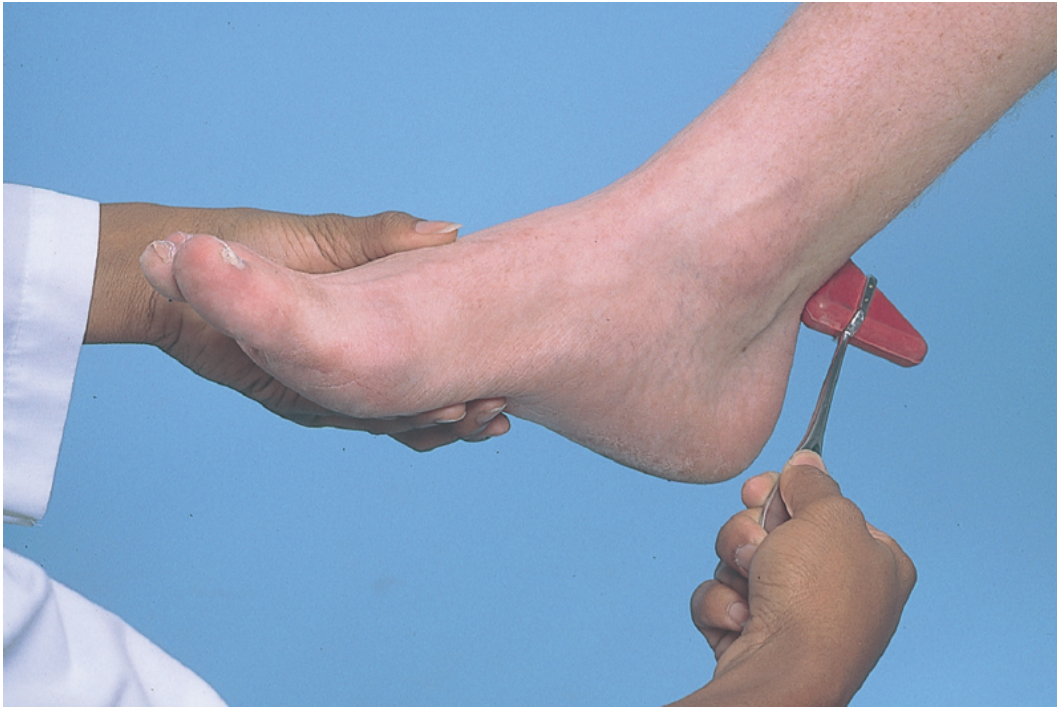

FIGURE 24-57. Achilles/ankle reflex (S1)—patient sitting.

The slowed relaxation phase of reflexes in *hypothyroidism* is often best detected during the ankle reflex.

When the patient is lying down, flex one leg at both hip and knee and rotate it externally so that the lower leg rests across the opposite shin. Then dorsiflex the foot at the ankle and strike the Achilles tendon (Fig. 24-58).



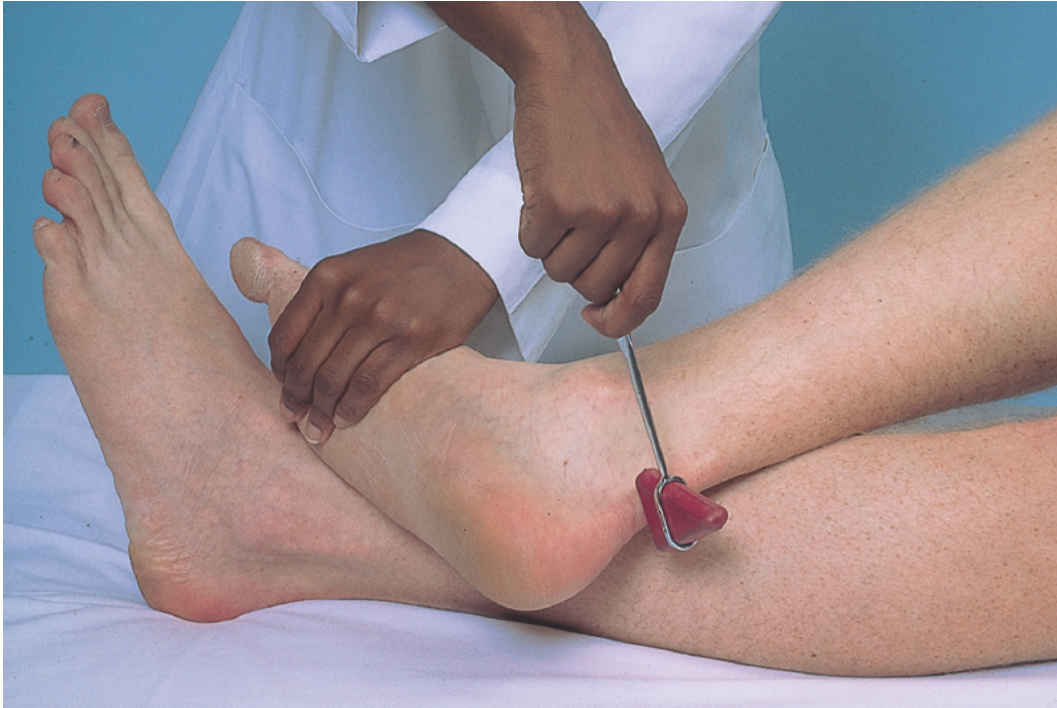

FIGURE 24-58. Achilles/ankle reflex (S1)—patient supine.

Clonus.

If the reflexes seem hyperactive, test for ankle **clonus**. Support the knee in a partly flexed position. With your other hand, dorsiflex and plantar flex the foot a few times while encouraging the patient to relax, then sharply dorsiflex the foot and maintain it in dorsiflexion (Fig. 24-59). Look and feel for rhythmic oscillations between dorsiflexion and plantar flexion. Normally the ankle does not react to this stimulus and will remain held in dorsiflexion. There may be a few clonic beats if the patient is tense or has exercised.



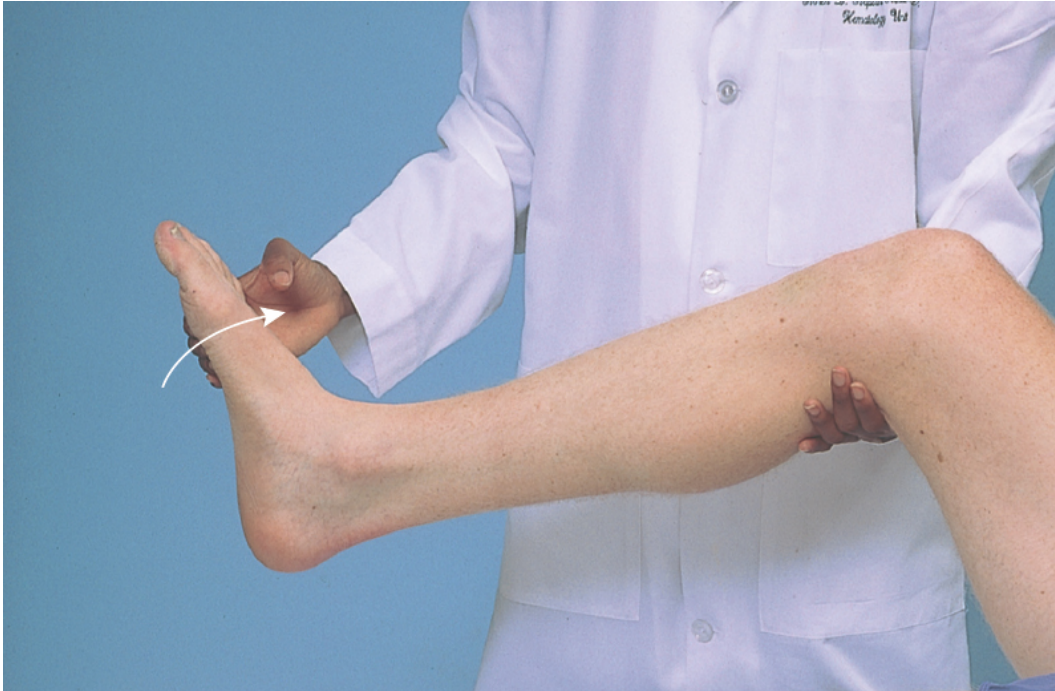

FIGURE 24-59. Testing for ankle clonus.

Sustained clonus points to CNS disease affecting the corticospinal tract. Clonus must be present for a reflex to be graded 4 (see p. 891).

Other joints may display clonus. A sharp downward displacement of the patella, for example, may elicit patellar clonus in the extended knee. *Spreading* of reflexes to adjacent muscle groups can also indicate hyperreflexia, for example flexion of the fingers in response to testing the biceps reflex.

Cutaneous or Superficial Stimulation Reflexes

Abdominal Reflexes.

Test the abdominal reflexes by lightly but briskly stroking each side of the abdomen, above (T8, T9, T10) and below (T10, T11, T12) the umbilicus in the directions illustrated (Fig. 24-60). Use a key, the wooden end of a cotton-tipped applicator, or the handle of your reflex hammer. Note the contraction of the abdominal muscles and movement of the umbilicus toward the stimulus. If obesity or previous abdominal surgery masks the abdominal reflexes, retract the patient's umbilicus away from the side being tested with

your finger and feel for the muscular contraction. Abdominal reflexes may be difficult to elicit. Asymmetry (left-to-right or above and below the umbilicus) is most compelling.

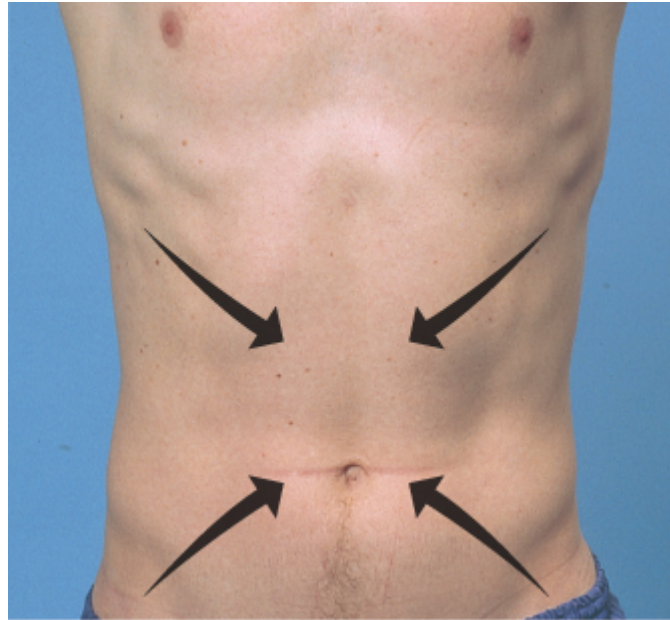

FIGURE 24-60. Direction of light touch while testing for abdominal reflexes.

Abdominal reflexes may be absent in both central and peripheral nerve disorders.

Plantar Response (Corticospinal Tract).

Using a key or the wooden end of an applicator stick, stroke the lateral aspect of the sole from the heel to the ball of the foot, curving medially across the ball (Fig. 24-61). Use the lightest stimulus needed to provoke a response but increase firmness if necessary. Closely observe movement of the big toe, normally plantar flexion.



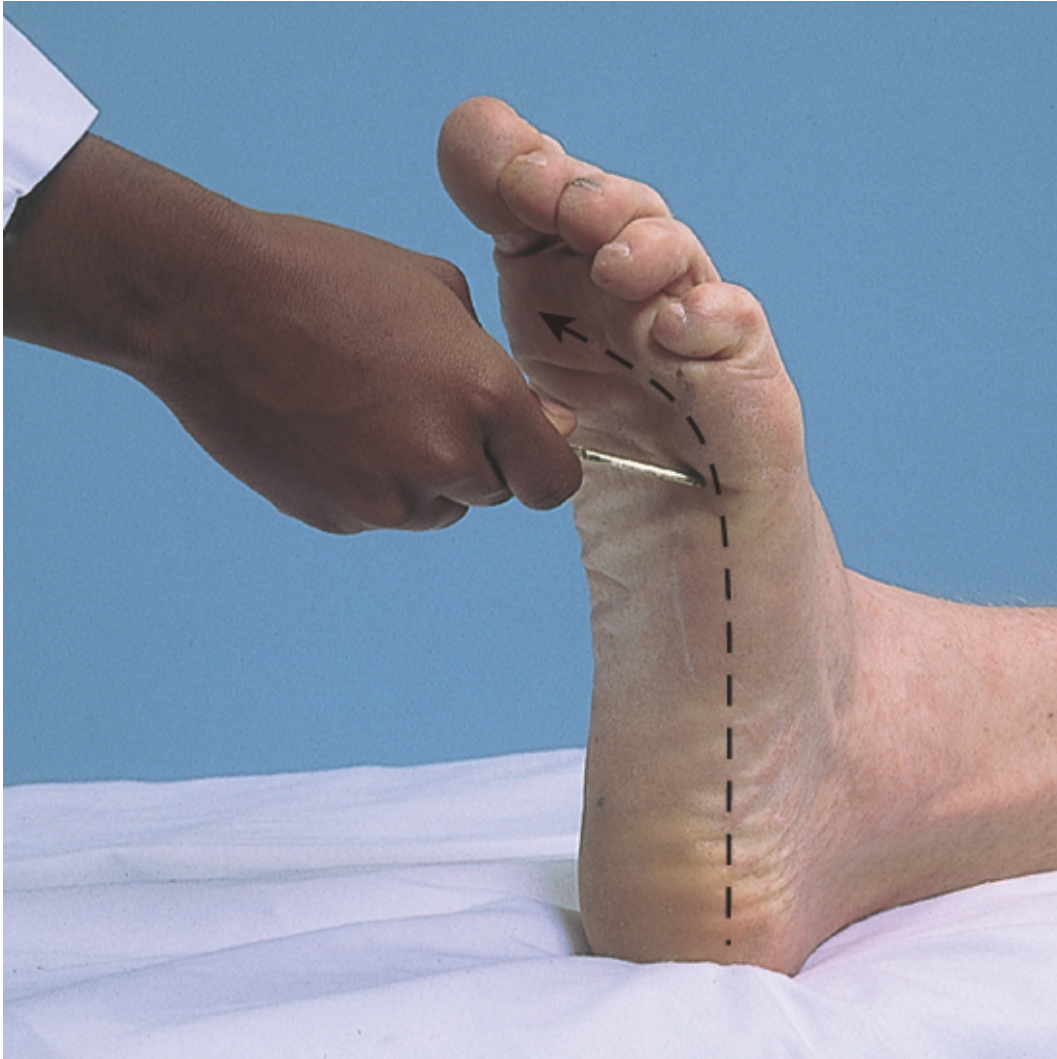

FIGURE 24-61. Testing the plantar response.

Dorsiflexion of the big toe is a *positive Babinski response* (Fig. 24-62), arising from a CNS lesion affecting the corticospinal tract (sensitivity ~50%; specificity 99%).⁷⁴ The Babinski response can be transiently positive in unconscious states from drug or alcohol intoxication and during the postictal period following a seizure.



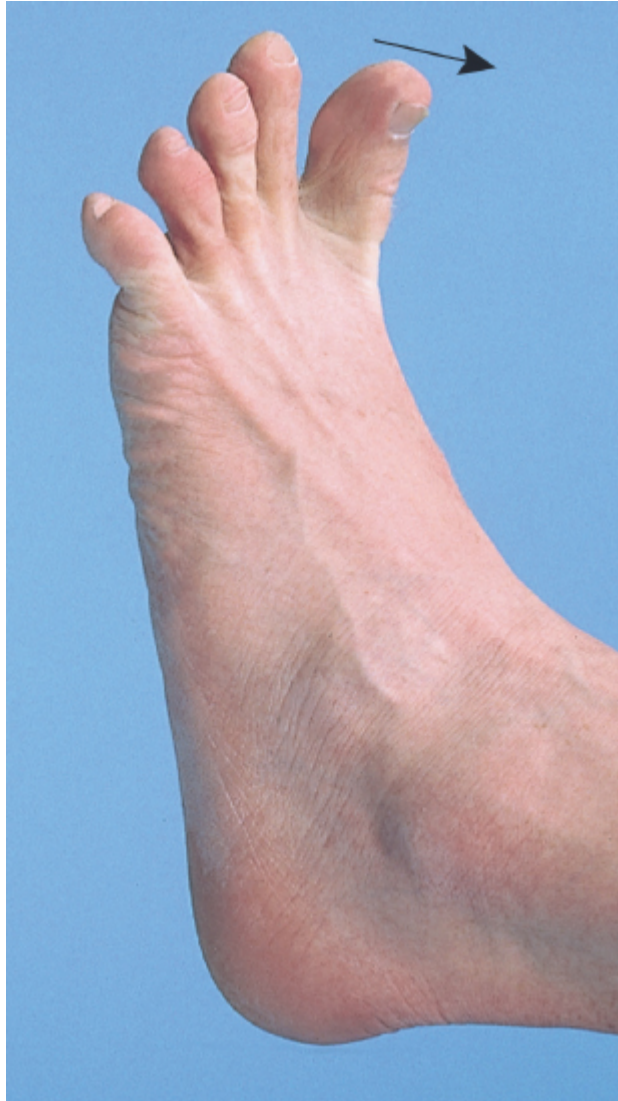

FIGURE 24-62. Abnormal plantar response (*Babinski* response). Note dorsiflexion of big toe.

Some patients withdraw from this stimulus by flexing the hip and the knee. Hold the ankle, if necessary, to complete your observation. At times, it is difficult to distinguish withdrawal from a Babinski response.

Dorsiflexion of the big toe may be accompanied by fanning the other toes apart known as a positive Babinski response.

Anal (Anocutaneous) Reflex.

Using the broken end of an applicator stick, lightly stroke the anus on both sides. Watch for reflex contraction of the external anal sphincter. Detection of

the reflex contraction is facilitated by placing a gloved finger in the anus during digital testing.

Loss of the anal (anocutaneous) reflex suggests a lesion in the S2–S3–S4 reflex arc, seen in cauda equina lesions.

SPECIAL TECHNIQUES

Meningeal Signs

Perform these maneuvers whenever you suspect meningeal inflammation from meningitis or subarachnoid hemorrhage.

Inflammation in the subarachnoid space causes resistance to movement that stretches the spinal nerves and meninges.

Although these meningeal signs have low specificity, specificity is increased if other signs and symptoms (fever, recent onset of headache) suggestive of meningitis are present.⁷⁵

The sensitivity of these maneuvers is reduced in the very old and very young, patients who have received analgesia, and patients with viral meningitis.

Nuchal Rigidity.

First, make sure there is no injury or fracture to the cervical vertebrae or cervical cord. In trauma settings, this often requires radiologic evaluation. Then, with the patient supine, place your hands behind the patient's head and flex the neck forward, if possible until the chin touches the chest. Normally the neck is supple, and the patient can easily bend the head and neck forward.

Nuchal rigidity (neck stiffness with resistance to flexion) is found in ~84% of patients with acute bacterial meningitis and 21% to 86% of patients with subarachnoid hemorrhage.⁷⁶ It is most reliably present in severe meningeal inflammation, but its overall diagnostic accuracy is low.⁷⁷

Brudzinski Sign.

As you flex the neck, watch the hips and knees in reaction to your maneuver. Normally they should remain relaxed and motionless.

Flexion of both the hips and knees is a *positive Brudzinski sign*.

Kernig Sign.

Flex the patient's leg at both the hip and the knee, and then slowly extend the leg and straighten the knee (Fig. 24-63). Discomfort behind the knee during full extension is normal but should not produce pain.



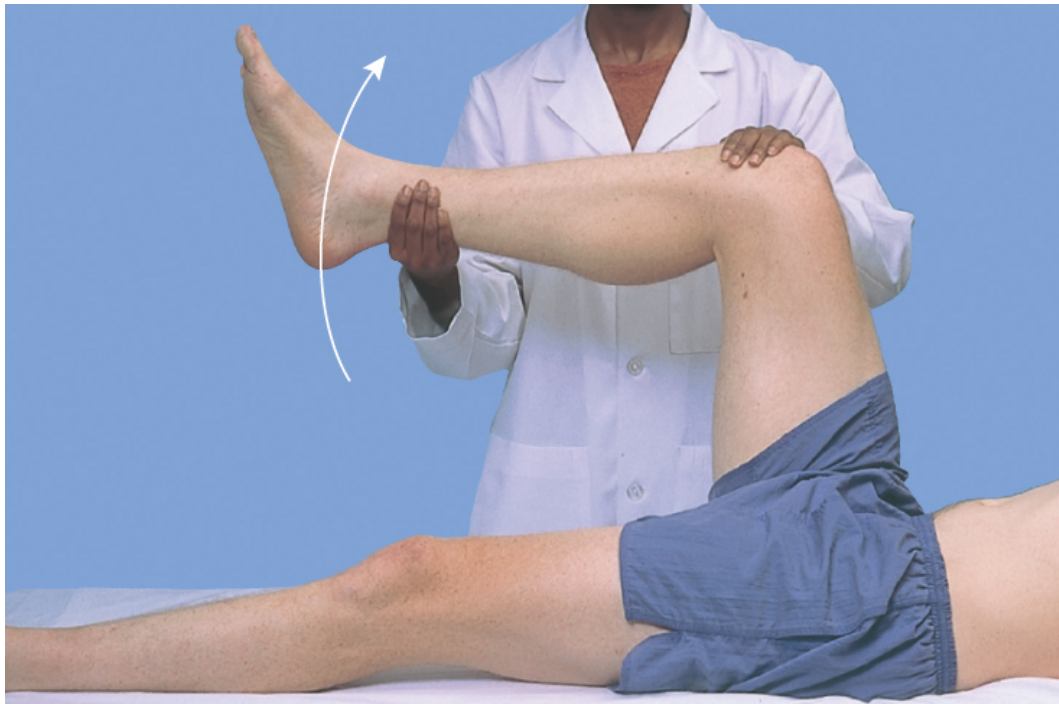

FIGURE 24-63. Testing for Kernig sign.

Pain and increased resistance to knee extension are a *positive Kernig sign*.

The frequency of Brudzinski and Kernig signs in patients with meningitis has a reported range of 5% to 60%.⁷⁶ Sensitivity and specificity for Brudzinski and Kernig signs are reported as ~5% and 95% in limited study sets but are used in emerging scoring systems and merit more systematic investigation.^{77,78}

Meningitis may be present in older adult patients in the absence of these signs, and in those without meningitis, the Kernig sign was positive in 12% and the Brudzinski sign was positive in 8%.^{79,80}

The mechanism of this sign is similar to the positive straight-leg raise test. Irritation or compression of a lumbar or sacral nerve root or the sciatic nerve causes radicular or sciatic pain radiating into the leg when the nerve is stretched by extending the leg.

Jolt Accentuation of Headache (JAH).

Have the patient rotate their head side to side (as if nodding no) at a speed of 2 to 3 times per second. The test is positive if this maneuver worsens headache.

Although a positive JAH strongly increases the possibility of meningitis, a negative result is not able to rule out the presence of acute meningitis.⁸¹

Lumbosacral Radiculopathy: Straight-Leg Raise

If the patient has low back pain that radiates down the thigh and leg, commonly called *sciatica* if in the sciatic nerve distribution, test straight-leg raising on each side in turn. Place the patient in the supine position. Raise the patient's relaxed and straightened leg, flexing the thigh at the hip (Fig. 24-64). Some examiners first raise the patient's leg with the knee flexed, then extend the leg.



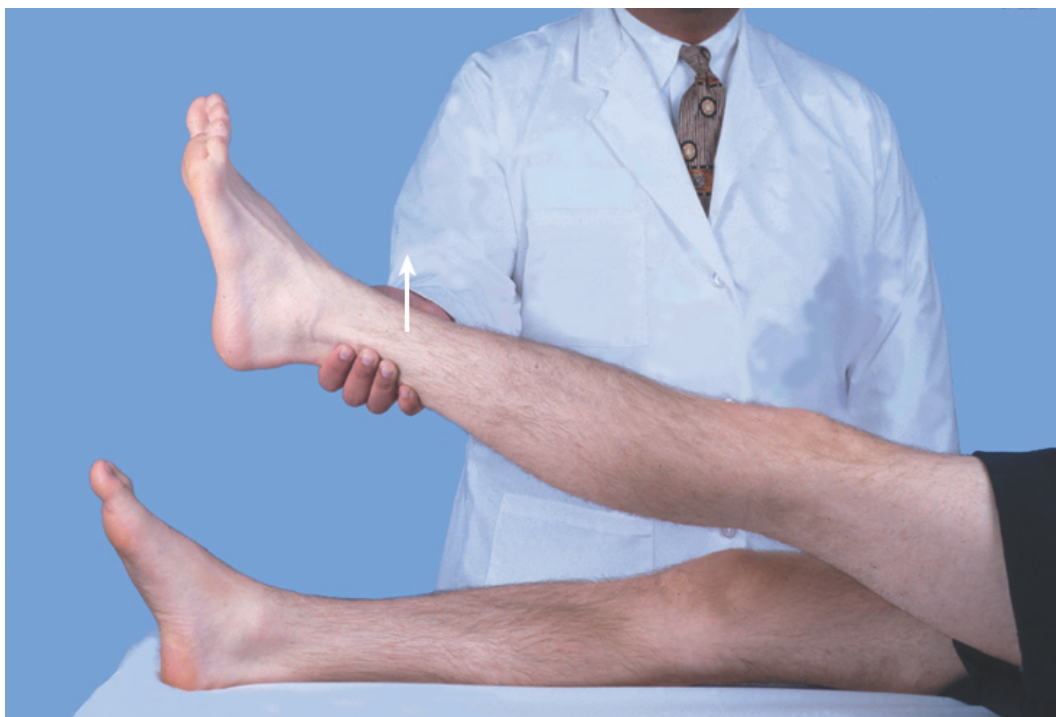

FIGURE 24-64. Testing for lumbosacral radiculopathy with the straight-leg raise.

See [Table 23-4](#), Low Back Pain, pp. 828–829.

Compression of the spinal nerve root as it passes through the vertebral foramen causes a painful radiculopathy with associated muscle weakness and dermatomal sensory loss, commonly from a herniated disc. More than 95% of disc herniations in the lumbar spine occur at L4–L5 or L5–S1, where the spine angles sharply posterior. Look for ipsilateral leg wasting or weak ankle dorsiflexion, which make the diagnosis five times more likely.⁸²

Assess the degree of elevation at which pain occurs, the quality and distribution of the pain, and the effects of foot dorsiflexion. Tightness or discomfort in the buttocks or hamstrings is common during these maneuvers and should not be interpreted as “radiating pain” or a positive test.

Pain radiating into the ipsilateral leg is a *positive straight leg test* for *lumbosacral radiculopathy*. Foot dorsiflexion can further increase leg pain in *lumbosacral radiculopathy*, *sciatic neuropathy*, or both. Increased pain when the contralateral healthy leg is raised is a *positive crossed straight-leg raise sign*.

These maneuvers stretch the affected nerve roots and sciatic nerve.

If positive, be sure to examine motor and sensory function and reflexes at the lumbosacral levels.

Sensitivity and specificity of positive ipsilateral straight-leg raise for lumbosacral radiculopathy in patients with sciatica are relatively low, with an LR of only 1.5. For the crossed straight-leg raise the LR is higher, 3.4.⁸²

Asterixis (Flapping Tremor)

Ask the patient to “stop traffic” by extending both arms, with wrists dorsiflexed and fingers spread (Fig. 24-65). Observe for abnormal “flapping” tremor at the wrist. Watch for 30 seconds, encouraging the patient to maintain this position.

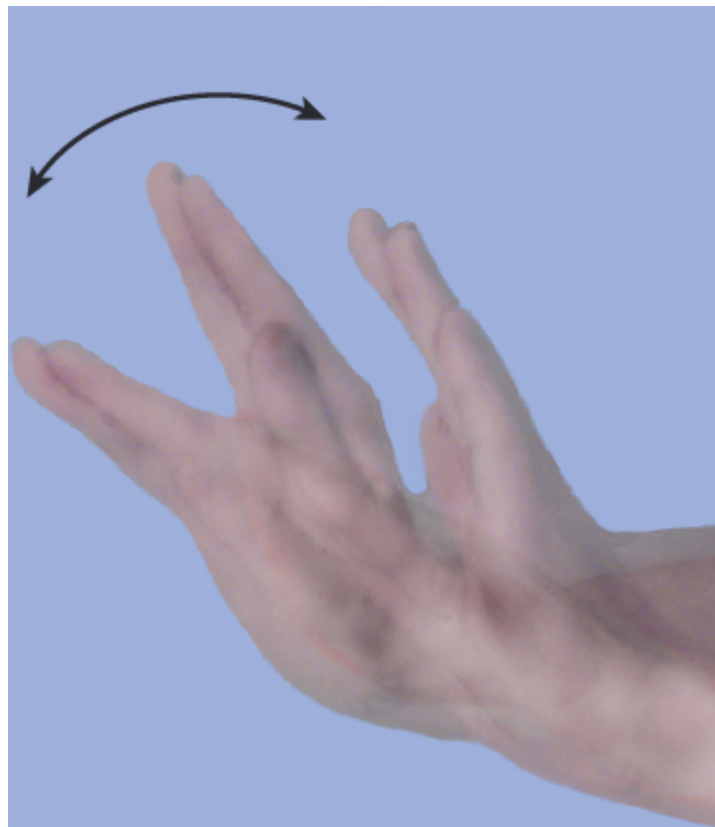

FIGURE 24-65. Testing for asterixis.

Sudden, brief loss of muscle tone manifest as nonrhythmic flexion of the hands and fingers followed by recovery indicates asterixis and suggests metabolic encephalopathy as seen in liver disease, uremia, and hypercapnia.

Asterixis is caused by abnormal function of the diencephalic motor centers that regulate agonist and antagonist muscle tone and maintain posture.⁸³

Assessing the Comatose Patient

Coma, a state of impaired arousal and awareness, signals a potentially life-threatening event affecting the two hemispheres, the brainstem, or both. Accurate assessment of the severity of the insult and its underlying cause is critical.^{84–88} Although arousal and awareness are interrelated, “a change in one is not always associated with a similar change in the other.”⁸⁹

Arousal (wakefulness) depends on the ascending reticular activating system of the brainstem which projects through the thalamus to several areas of the cortex, which “processes, integrates, and gives context to the information provided to it thus generating awareness. Injury to any of these areas or their connections can result in impaired consciousness.” The usual sequence of history, physical examination, and laboratory evaluation does not apply. Instead, you must:

- First assess and stabilize the ABCs (airway, breathing, and circulation)

Be familiar with the Glasgow Coma Scale.⁹⁰ See Table 24-13, Glasgow Coma Scale, p. 929.

- Assess the patient’s level of consciousness
- Perform a neurologic examination. Identify any focal or asymmetric findings and determine if the cause of impaired consciousness is structural or metabolic.

See Table 24-14, Metabolic and Structural Coma, p. 930.

- Obtain information from relatives, friends, or witnesses to establish the speed of onset and duration of unconsciousness, any warning symptoms,

precipitating factors, or previous episodes, and the premorbid appearance and behavior of the patient. Any history of past medical and mental disorders is also important.

During your examination, remember two cardinal DON'Ts ([Box 24-10](#)).

Box 24-10. “Don’ts” When Assessing the Comatose Patient

- *Don’t* dilate the pupils, which serve as an important clue to the underlying cause of coma (structural vs. metabolic) and may warn of life-threatening cerebral herniation syndromes.
- *Don’t* flex the neck if there is any question of trauma to the head or neck. Immobilize the cervical spine and obtain imaging first to rule out fractures of the cervical vertebrae that could compress and damage the spinal cord.

See [Table 24-15](#), [Pupils in Comatose Patients](#), p. 931.

Airway, Breathing, and Circulation.

Brain injury significant enough to cause coma can compromise respiratory and circulatory function. Quickly check the patient’s color and pattern of breathing. Inspect the posterior pharynx and listen over the trachea for stridor to make sure the airway is clear. If respirations are slowed or shallow, or if the airway is obstructed by secretions, consider options for maintaining the airway open while stabilizing the cervical spine.

See [Table 15-4](#), [Abnormalities in Rate and Rhythm of Breathing](#), p. 480.

Assess the remaining vital signs: pulse, blood pressure, and temperature. If hypotension or hemorrhage is present, establish intravenous access and begin intravenous fluids. (Further emergency management and laboratory studies are beyond the scope of this text.)

Neurologic Evaluation of the Comatose Patient

Level of Consciousness. Level of consciousness primarily reflects the patient’s capacity for arousal, or wakefulness. Testing targets the amount of stimulation required to arouse the patient as well as the activity the patient can then sustain. Think of this as your mental status examination in the comatose patient.

Five clinical levels of consciousness are listed in [Box 24-11](#), with related techniques for examination. Increase your stimuli in a stepwise manner, depending on the patient’s response. [When you examine patients with an altered level of consciousness, describe and record exactly what you see and hear. Imprecise use of terms such as lethargy, obtundation, stupor, or coma may mislead other examiners.](#)

Respirations. Observe the rate, rhythm, and pattern of respiration. Because neural structures that govern breathing in the cortex and brainstem overlap with those that govern consciousness, abnormalities of respiration often occur in coma.

[See Table 15-4, Abnormalities in Rate and Rhythm of Breathing, p. 480.](#)

Brainstem Reflexes. It is possible to assess the majority of the cranial nerves in the comatose patient by observing the patient and testing brainstem reflexes ([Box 24-12](#)). The presence or absence of these reflexes provides information about the health of the brainstem, helps localize structural causes of coma, and informs prognosis.

[Determining prognosis after coma is complex and is complicated by use of therapeutic hypothermia. Research targets include clinical examination, EEG patterns, serum biomarkers, and imaging. Careful neurologic examination remains a mainstay of prognosis, especially after 72 hours.⁹¹](#)

Box 24-11. Maneuvers for Testing Level of Consciousness (Arousal) and Expected Patient Response		
Level	Maneuvers for Testing Arousal	Expected Patient Response
Alertness	Speak to the patient in a normal tone of voice.	The alert patient opens the eyes, looks at you, and responds fully and appropriately to stimuli (arousal intact).
Lethargy	Speak to the patient in a <i>loud voice</i> . For example, call the patient’s name or ask, “How are you?”	The lethargic patient appears drowsy but opens the eyes and looks at you, responds to questions, and then falls asleep.

Obtundation	Apply <i>tactile</i> stimulus by gently shaking the patient as if awakening a sleeper.	The obtunded patient opens the eyes and looks at you but responds to you slowly and is somewhat confused. Alertness and interest in the environment are decreased.
Stupor	Apply a <i>painful</i> stimulus (Fig. 24-66). For example, pinch a tendon, rub the sternum, or roll a pencil across a nail bed. (No stronger stimuli needed!)	The stuporous patient arouses from sleep only after painful stimuli. Verbal responses are slow or even absent. The patient lapses into an unresponsive state when the stimulus ceases. There is minimal awareness of self or the environment.
Coma	Apply repeated painful stimuli to the trunk and extremities.	A comatose patient remains unarousable with eyes closed. There is no evident response to inner need or external stimuli.

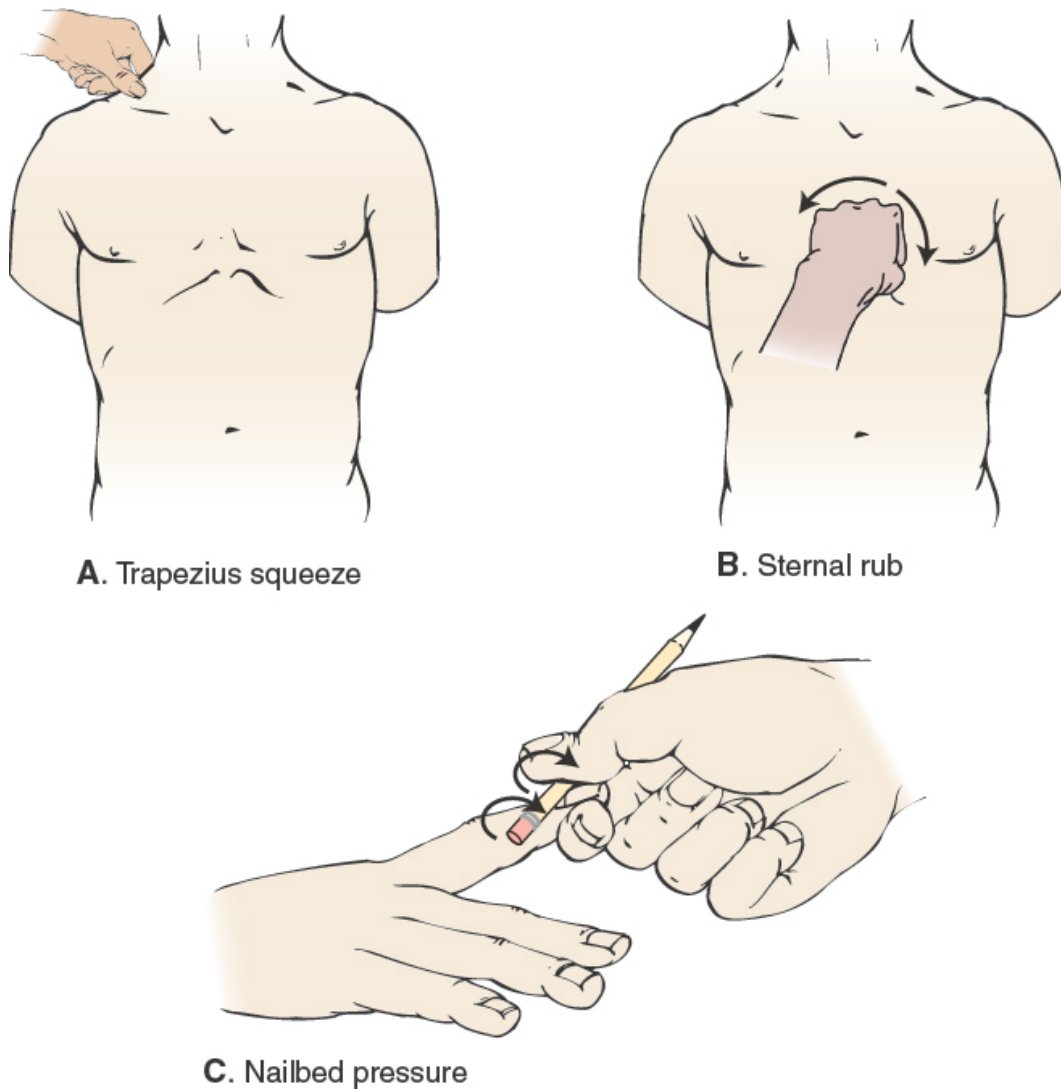

FIGURE 24-66. Maneuvers for testing arousal. **A:** Trapezius squeeze. **B:** Sternal rub. **C:** Nailbed pressure. (Modified from Morton PG, Fontaine DK. *Critical Care Nursing*. 11th ed. Wolters Kluwer; 2018, Fig. 36-5.)

Box 24-12. Assessing Cranial Nerves in a Comatose Patient

Examination Maneuver	Cranial Nerves Tested
Pupillary light reflex	II, III
Ocular position and movement	III, IV, VI
Oculocephalic reflex	III, IV, VI, VIII
Oculovestibular reflex with caloric stimulation	III, IV, VI, VIII
Corneal reflex	V, VII

Facial asymmetry, grimace in response to painful stimulus	VII
Gag reflex	IX, X

Pupillary Light Reflex (CNs II, III). Observe the size and equality of the pupils and test their reaction to light. The presence or absence of the light reaction is one of the most important signs distinguishing structural from metabolic causes of coma. The light reaction often remains intact in metabolic coma.

See Table 24-15, Pupils in Comatose Patients, p. 931.

Structural lesions from stroke, abscess, or tumor mass may lead to asymmetrical pupils and loss of the light reaction.

Ocular Position and Movement (CNs II, IV, VI). Observe the position of the eyes and eyelids at rest. Check for horizontal deviation of the eyes to one side (*gaze preference*). When the oculomotor pathways are intact, the eyes look straight ahead.

In structural hemispheric lesions, the eyes “look at the lesion” in the affected hemisphere. In a unilateral pontine lesion or in seizure affecting one hemisphere, the eyes “look away” from the affected side.

Oculocephalic Reflex (CNs III, IV, VI, VIII). The *oculocephalic reflex* helps assess brainstem function in the comatose patient. Holding the upper eyelids open so that you can see the eyes, turn the head quickly, first to one side and then to the other (Fig. 24-67). Make sure the patient has no neck injury before performing this test.



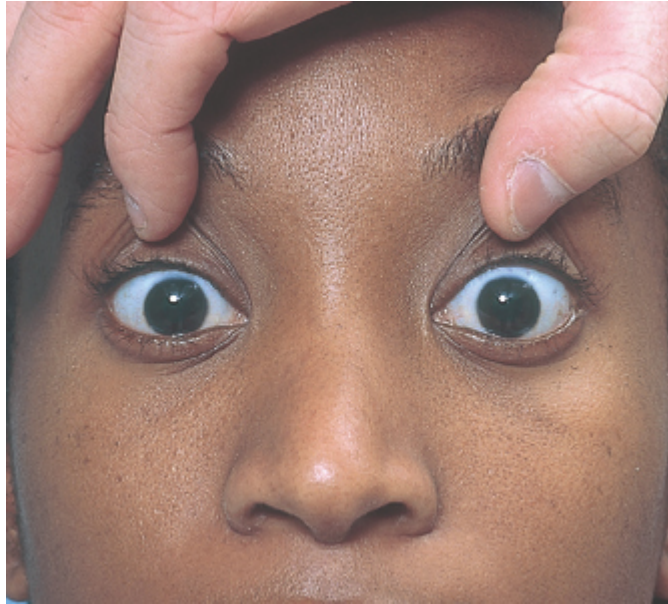

FIGURE 24-67. Testing the oculoccephalic reflex (CNs III, IV, VI, VIII).

In a comatose patient with an intact brainstem, as the head is turned in one direction, the eyes move toward the opposite side (*doll's eye movements*), as shown in [Figure 24-68](#).



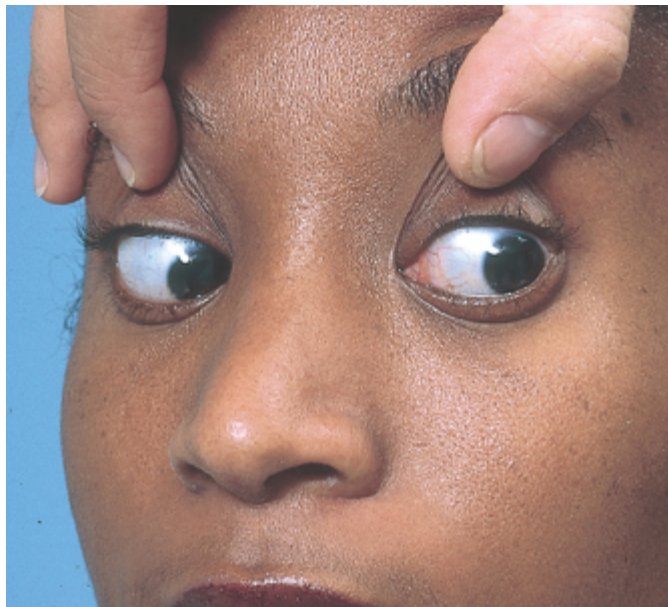

FIGURE 24-68. Oculoccephalic reflex intact. Note movement of eyes toward left on head turn toward right (doll's eye movement).



FIGURE 24-69. Oculocephalic reflex absent. Note loss of movement of eyes toward left on head turn toward right.

In a comatose patient with absent doll's eye movements, the eyes continue to look straight ahead, with no movement relative to head position. This is suspicious for a lesion of the midbrain or pons (Fig. 24-69).

Oculovestibular Reflex with Caloric Stimulation (CNs III, IV, VI, VIII). If the oculocephalic reflex is absent and you seek further testing of brainstem function, test the *oculovestibular reflex*. Note that this test is usually not performed in an awake patient.

Make sure the eardrums are intact and the ear canals clear. Elevate the patient's head to 30 degrees to perform the test accurately. Place a towel or basin under the ear to catch any water that spills over. With a large syringe, inject ice water through a small catheter that is lying in (but not plugging) the ear canal. Watch for deviation of the eyes in the horizontal plane. You may need to use up to 120 mL of ice water to elicit a response. In the comatose patient with an *intact brainstem*, the eyes drift *toward* the irrigated ear. Repeat on the opposite side, waiting 3 to 5 minutes, if necessary, for the first response to disappear.

No response to stimulation indicates brainstem injury.

Corneal Reflex (CN V, VII). Test the *corneal reflex*. Avoiding the eyelashes, lightly touch the cornea (not just the conjunctiva) with a fine wisp of cotton (Fig. 24-70). Inspect for blinking of both eyes, the normal reaction to this stimulus. In the comatose patient, the eyelids may need to be held open. The sensory limb of this reflex is carried by CN V, and the motor response by CN VII on both sides.



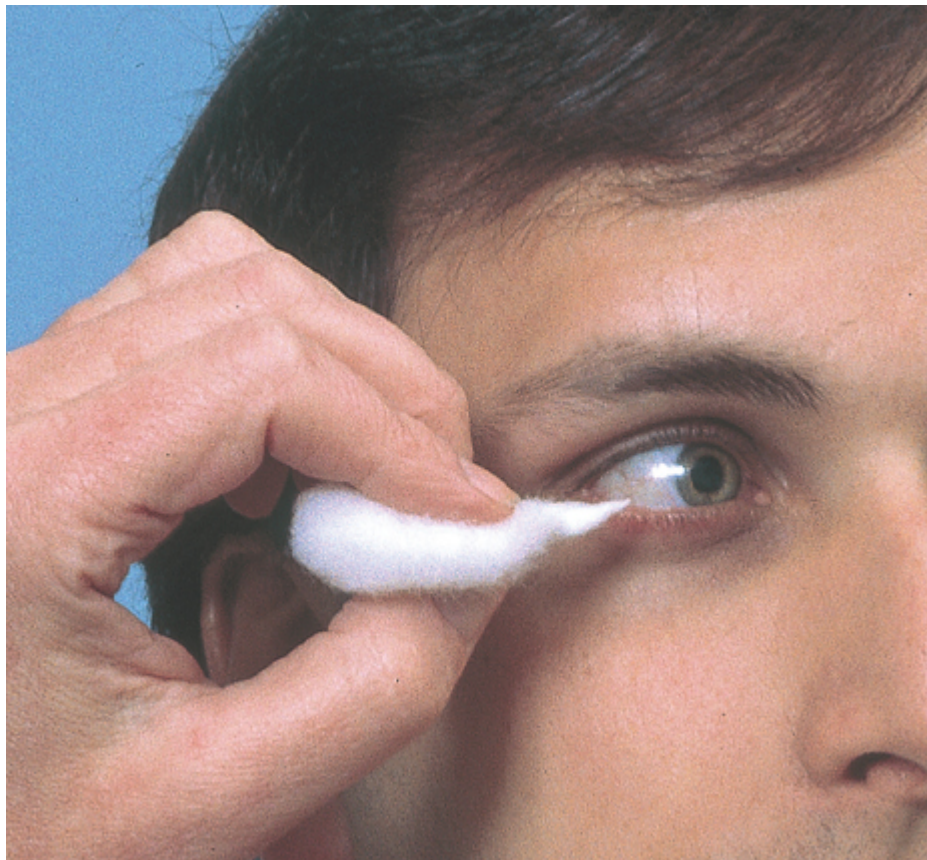

FIGURE 24-70. Testing the corneal reflex (CNs V, VII).

Corneal reflexes can also be assessed in the awake patient and may be useful if sensory testing seems unreliable. Ask the patient to look up and away from you and approach from the opposite side, out of the patient's line of vision. If the patient is apprehensive, touching the conjunctiva first may be helpful. Contact lenses interfere with this testing.

Blinking is absent in both eyes in CN V lesions and on the side of weakness in lesions of CN VII.

Absent blinking and sensorineural hearing loss occur in *acoustic neuroma*.

Gag Reflex (CN IX, X) . This reflex consists of elevation of the tongue and soft palate and constriction of the pharyngeal muscles. Using a cotton tipped applicator, stimulate the back of the throat lightly on each side in turn and observe the gag reflex. The gag reflex can also be tested in awake patients but may be diminished in many awake healthy people.

Unilateral absence of this reflex suggests a lesion of CN IX, and perhaps CN X.

Observe the patient's posture and movement. If there is no spontaneous movement, you may need to apply a painful stimulus (see [Fig. 24-66](#)). Classify the resulting pattern of movement as:

See [Table 24-11, Abnormal Body Postures](#), p. 927. Two stereotypic responses predominate in coma: decorticate rigidity and decerebrate rigidity.

- *Normal–avoidant*—the patient purposefully pushes the stimulus away or withdraws
- *Stereotypic*—the stimulus evokes abnormal postural responses of the trunk and extremities
- *Flaccid paralysis or no response*—no response on one side suggests a corticospinal tract lesion

Test muscle tone by grasping each forearm near the wrist and raising it to a vertical position. Note the position of the hand, which is usually only slightly flexed at the wrist ([Fig. 24-71](#)).

The hemiplegia of acute cerebral infarction is usually flaccid at first. The limp hand drops to form a right angle with the wrist ([Fig. 24-72](#)).



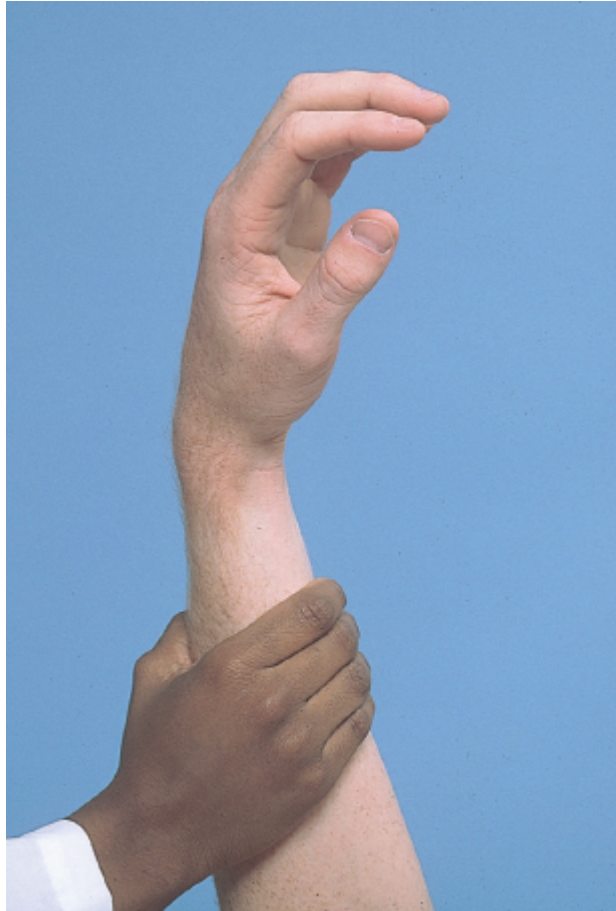

FIGURE 24-71. Testing muscle tone in the arm.



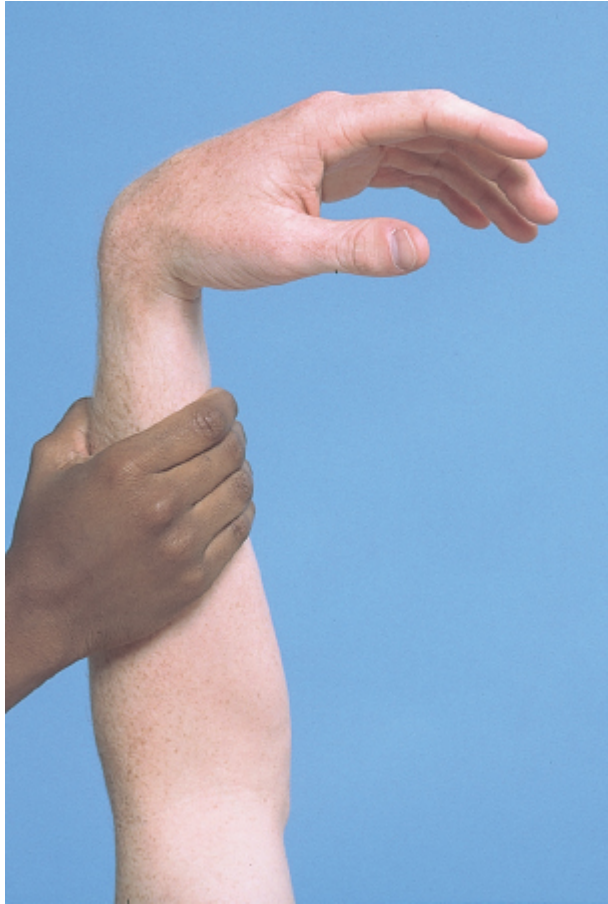

FIGURE 24-72. Arm tone flaccid. Note flexed wrist.

Then lower the arm to about 12 or 18 in off the bed and drop it. Watch how it falls. A normal arm drops somewhat slowly.

A flaccid arm drops rapidly, like a rock.

Support the patient's flexed knees. Then extend one leg at a time at the knee and let the leg fall ([Fig. 24-73](#)). Compare the speed with which each leg falls.

In acute hemiplegia, the flaccid leg falls more rapidly.



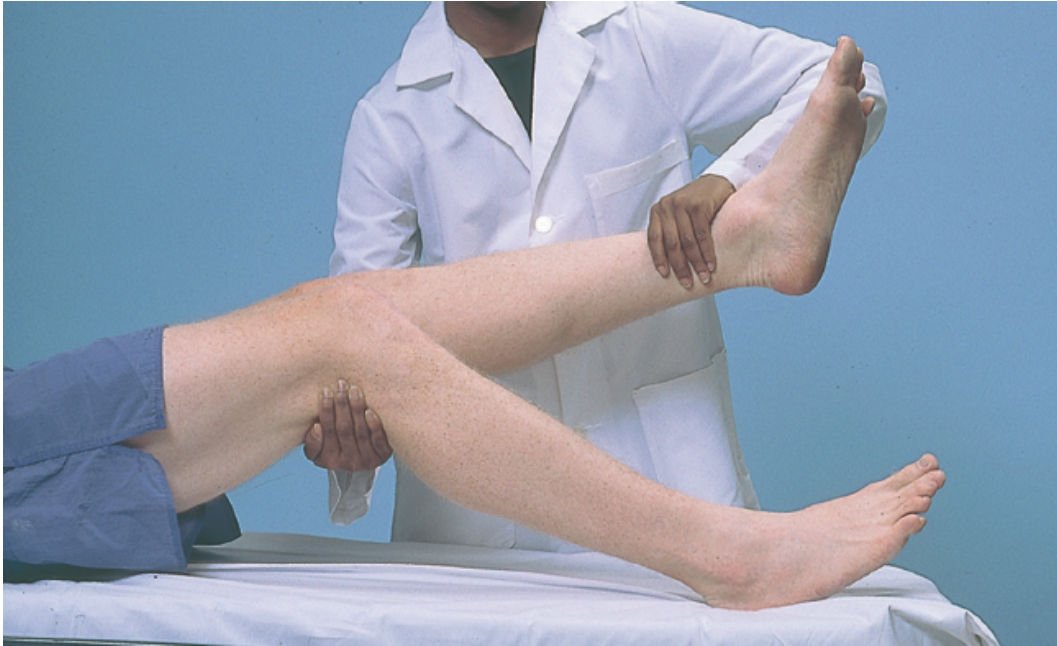

FIGURE 24-73. Testing muscle tone in the leg.

Flex both legs so that the heels rest on the bed and then release them. The normal leg returns slowly to its original extended position.

In acute hemiplegia, the weak leg falls rapidly into extension, with external rotation at the hip.

Further Examination.

Coordination and gait cannot be tested. The sensory examination may be limited to response to painful stimuli. Reflexes can be tested just as in an awake patient. Test for meningeal signs if indicated.

Meningeal signs are suspicious for meningitis or subarachnoid hemorrhage.

As you proceed with your physical examination, include the following assessments.

- Check for unusual odors.

Consider alcohol, liver failure, or uremia.

- Inspect for abnormalities of the skin, including color, moisture, evidence of bleeding disorders, needle marks, and other lesions.

Note any jaundice, cyanosis, or the cherry red color of carbon monoxide poisoning.

- Inspect and palpate the scalp and skull for signs of trauma.

Look for bruises, lacerations, or swelling.

- Examine the fundi carefully.

Examine closely for papilledema, an important sign of elevated intracranial pressure.

- Inspect the ears and nose and examine the mouth and throat.

Blood or cerebrospinal fluid in the nose or the ears suggests a skull fracture; otitis media suggests a possible brain abscess. Tongue injury suggests a seizure.

RECORDING YOUR FINDINGS

Note that initially you may use sentences to describe your findings; later you will use phrases. The style below contains phrases appropriate for most write-ups. Note the five components of the examination and write-up of the nervous system.

Recording the Nervous System Examination

“Mental Status: Alert, relaxed, and cooperative. Thought process coherent. Oriented to person, place, and time. Speech is fluent, follows commands. Detailed cognitive testing deferred. **Cranial Nerves:** I—not tested; II through XII intact. **Motor:** Normal muscle bulk and tone. Strength 5/5 throughout. No pronator drift. Cerebellar—Rapid alternating movements (RAMs), finger-to-nose (F→N), heel-to-shin (H→S) intact. Gait with normal stance and stride. **Sensory:** Pinprick, light touch, position, and vibration intact. Romberg—maintains balance with eyes closed. **Reflexes:** 2+ and symmetric with plantar reflexes downgoing.”

OR

“Mental Status: The patient is alert and tries to answer questions but has difficulty finding words. **Cranial Nerves:** I—not tested; II—visual acuity intact; visual fields full; II, III—pupils are equal and reactive to light. III, IV, VI—extraocular movements intact; V—temporal and masseter strength intact, corneal reflexes present; VII—prominent right facial droop and flattening of right nasolabial fold, left facial movements intact; VIII—hearing intact bilaterally to whispered voice; IX, X—gag intact; XI—strength of sternocleidomastoid and trapezius muscles 5/5; XII—tongue midline. **Motor:** Normal bulk. Spasticity in the right arm and right leg. Strength in right biceps, triceps, iliopsoas, gluteals, quadriceps, hamstring, and ankle flexor and extensor muscles 3/5; strength in comparable muscle groups on the left 5/5. Right pronator drift present. Gait—unable to test. Cerebellar—unable to test on right due to right arm and leg weakness; RAMs, F→N, H→S intact on left. **Sensory:** decreased sensation to pinprick over right face, arm, and leg; intact on the left. Stereognosis and two-point discrimination not tested. Romberg—unable to test due to right leg weakness. **Reflexes** (can record in two ways):

	Biceps	Triceps	Brach	Knee	Ankle	Plantar
RT	++++	++++	++++	++++	++++	↑
LT	++	++	++	++	+	↓



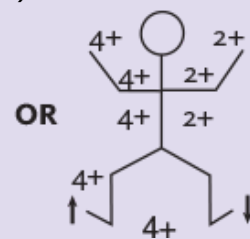

These findings are suspicious for left hemispheric cerebral infarction in the distribution of the left middle cerebral artery, with right-sided hemiparesis.

HEALTH PROMOTION AND COUNSELING: EVIDENCE AND RECOMMENDATIONS

Important Topics for Health Promotion and Counseling

- Preventing cerebrovascular disease
- Screening for asymptomatic carotid artery stenosis
- Screening for peripheral neuropathy
- Herpes zoster vaccination (see [Chapter 6](#), Health Maintenance and Screening, p. 186)
- Detecting the “three Ds”: delirium, dementia, and depression (see [Chapter 9](#), Cognition, Behavior, and Mental Status, pp. 265–266)

Preventing Cerebrovascular Disease

Stroke is an acute brain injury that can be caused by cerebrovascular ischemia (blockage in blood vessels to the brain) or hemorrhage (blood vessel rupture). Ischemic stroke subtypes include (1) cardioembolic (e.g., from atrial fibrillation); (2) large vessel atheroembolic (e.g., from carotid artery stenosis); (3) small vessel disease (also called lacunar infarcts; related to hypertension and diabetes); (4) other, including cervical artery dissection or a hypercoagulable state; and (5) cryptogenic, when no cause is found. Hemorrhagic stroke subtypes include (1) intraparenchymal; (2) subarachnoid; which can be either aneurysmal or nonaneurysmal; (3) subdural; or (4) epidural. Dural venous sinus thrombosis can also lead to infarction of brain tissue that is frequently hemorrhagic. About 87% of all strokes results from ischemia, 10% from intracerebral hemorrhage, and 3% from subarachnoid hemorrhage.⁹²

Nearly 800,000 persons in the United States have a stroke each year, with more than 600,000 occurring as first-ever events. Stroke is the fourth leading cause of death in the United States, killing about 140,000 persons each year. Stroke risk increases with age, although, in 2009, nearly a third of hospitalized stroke patients were younger than age 65 years.⁹³ Compared to men, women have a higher lifetime risk of stroke, and more women die each year from stroke; these disparities are partly attributable to women having a longer life expectancy. African Americans are at markedly increased risk for a first ischemic stroke and stroke mortality compared to whites. Stroke is a

leading cause of long-term disability, and annual total costs for stroke in the United States are an estimated 34 billion dollars.

Harms from stroke are often worsened because people do not recognize the warning signs of stroke and delay seeking medical care. Thrombolytic therapy is most effective in preventing permanent neurologic injury when administered within 4.5 hours of symptom onset.⁹⁴ Interventional therapies (e.g., clot retrieval) are now also widely used also, if patients present early. The American Heart Association/American Stroke Association encourages people to seek immediate medical attention if they have the following signs after stroke ([Box 24-13](#)).⁹⁵

Box 24-13. AHA/ASA Stroke Attack Warning Signs⁹⁶

- Sudden numbness or weakness of the face, arm, or leg
- Sudden confusion, trouble speaking or understanding
- Sudden trouble seeing in one or both eyes
- Sudden trouble walking, dizziness, or loss of balance or coordination
- Sudden severe headache

One of the strongest risk factors for stroke is a TIA, an episode of neurologic dysfunction that resolves within 24 hours.⁹² Following a TIA, 3% to 10% of patients have a stroke within 2 days and 9% to 17% within 90 days. Overall, about 15% of all strokes are preceded by a TIA. Short-term stroke risk following a TIA is highest in those age 60 years and older and those having diabetes, focal symptoms of weakness or impaired speech, and symptoms lasting more than 10 minutes.

[Box 24-14](#) shows potentially modifiable risk factors for stroke, many of which are also risk factors for coronary artery disease.^{92,96,97} Discussions about screening and behavioral interventions for these risk factors appear elsewhere in the textbook.

Box 24-14. Stroke Risk Factors—Primary Prevention for Ischemic Stroke

**Potentially Modifiable
Risk Factors**

Hypertension	Hypertension is the leading modifiable risk factor for both ischemic and hemorrhagic stroke. Pharmacologically reducing blood pressure significantly reduces stroke risk, particularly among African Americans and older adults.
Diabetes	Stroke risk is about doubled with diabetes, and 16% of patients with diabetes over age 65 will die of stroke. Achieving good blood pressure control and prescribing statins reduces stroke risk in diabetic patients, though the benefit of glycemic control is uncertain.
Atrial fibrillation	Atrial fibrillation increases the risk of ischemic stroke about fivefold, but risk can vary 20-fold among patients depending upon age; gender; and clinical conditions such as diabetes, vascular disease, hypertension, congestive heart failure, and previous cerebrovascular events. Antiplatelet agents and anticoagulants can reduce the risk for ischemic stroke. When considering antithrombotic therapy, experts recommend individual risk stratification into high-, moderate-, and low-risk groups to balance risk of stroke against risk of bleeding. All patients, however, with atrial fibrillation should be at least on aspirin (unless contraindicated), and all those except “low-risk” would benefit from escalation to anticoagulation (unless contraindicated).
Dyslipidemia	The associations between blood cholesterol levels and stroke incidence are inconsistent, though numerous studies have found high total cholesterol to be a risk factor for ischemic stroke. Statin treatment reduce the risk of all strokes by about 20% for patients with or at risk for atherosclerotic cardiovascular disease.
Smoking/tobacco use	Smoking is associated with a two- to fourfold increased risk of stroke compared to never smokers or former smokers who have quit for >10 years. Smoking cessation rapidly reduces the risk of stroke, but never to the level of never smokers.
Physical inactivity	Increased levels of physical activity are correlated with reduced stroke risk.
Chronic kidney disease	A low glomerular filtration rate is associated with an increased risk for stroke.
Weight	Obesity (body mass index >30 kg/m ²) is associated with a 64% increased risk for ischemic stroke. The effect of weight reduction on stroke risk has not been well evaluated.
Diet and nutrition	Higher consumption of red meat, sodium, or sugary or artificially sweetened beverages has been associated with increased stroke risk. Conversely, higher dietary intake of nuts, olive oil, fish, fruits, and vegetables is associated with a reduced risk for stroke.

Alcohol use	Heavy alcohol intake, by leading to hypertension, hypercoagulable states, atrial fibrillation, and reduced cerebral blood flow, is a risk factor for ischemic and hemorrhagic stroke. However, light or moderate alcohol consumption has been observed to have a protective against the risk of total and ischemic strokes.
Carotid artery disease	The estimated prevalence of clinically important carotid artery stenosis in the U.S. population over age 65 is 1%. Medical therapy, including statins, antiplatelet agents, treatment of diabetes and hypertension, and smoking cessation, can reduce the risk of stroke in individuals with asymptomatic carotid artery stenosis. Endarterectomy has the biggest role in symptomatic (TIA or stroke) patients; thus, experts recommend carotid endarterectomy only for selected asymptomatic patients with carotid artery stenosis >60% (provided that the surgeon and center have very low perioperative risks for stroke and mortality).
Sickle cell disease	Stroke at an early age is a common manifestation of sickle cell disease (SCD); the prevalence is 11% by age 20. Periodic red cell transfusions can reduce stroke risk in these patients.
Obstructive sleep apnea	Sleep apnea is an independent risk factor for stroke, particularly in men. Stroke risk increases with increasing sleep apnea severity as measured by the number of respiratory events (cessation or air flow reduction) per hour. Sleep apnea is usually treated with continuous positive airway pressure (CPAP), although its effectiveness for reducing stroke risk is unknown.

Screening for Asymptomatic Carotid Artery Stenosis

Carotid duplex ultrasound can accurately and safely detect significant (60% to 99%) carotid artery stenosis and is widely used for evaluating symptomatic persons. Although asymptomatic carotid artery stenosis is a stroke risk, it accounts for only a small proportion of ischemic strokes. Based on a systematic review, the United States Preventive Services Task Force (USPSTF) recommended against screening for asymptomatic carotid artery stenosis in the general adult population (grade D).⁹⁸ Studies have shown that carotid endarterectomy reduced the risk of stroke in asymptomatic patients with at least 50% to 60% carotid stenosis. However, the estimated absolute 5-year overall risk reduction for stroke or death was small, and there was a 2% to 3% risk for perioperative stroke and death.⁹⁷ Furthermore, the USPSTF found no evidence that ultrasound screening reduced the risk for ipsilateral stroke.

Screening for Diabetic Peripheral Neuropathy

Diabetes mellitus causes several types of peripheral neuropathy.⁹⁹ Many patients with diabetes are not aware they have neuropathy because they do not detect sensory loss because it is not painful to them, but they are still at risk for ulceration and injuries that may worsen and require amputation. Screening for neuropathy is therefore imperative. The most common neuropathy is distal symmetric polyneuropathy (DSPN), which is slowly progressive; often asymptomatic; and a risk factor for ulcerations, arthropathy, and amputation. DSPN accounts for about 75% of diabetic neuropathies, others include autonomic dysfunction, mononeuropathies, and polyradiculopathies. The prevalence of DSPN is estimated to be about 20% in patients with long-term type 1 diabetes and up to 50% among patients with long-term type 2 diabetes. Patients with symptomatic DSPN may report numbness; tingling; poor balance; or pain that is burning, stabbing, or electrical shock-like in the lower extremities. Maintaining tight glycemic control can prevent or delay the onset of neuropathy, particularly for patients with type 1 diabetes. Tight glycemic control alone is only modestly effective for patients with type 2 diabetes.⁹⁹ The American Diabetes Association recommends routinely examining the feet of patients with diabetes, assessing for neuropathy by testing either temperature or pinprick sensation, proprioception, ankle reflexes, vibration perception (with a 128-Hz tuning fork), and plantar light touch sensation (with a 10-g monofilament) as well as checking for skin breakdown, poor circulation, and musculoskeletal abnormalities.^{6,100}

Table 24-1. Disorders of the Central and Peripheral Nervous Systems

Central Nervous System Disorders



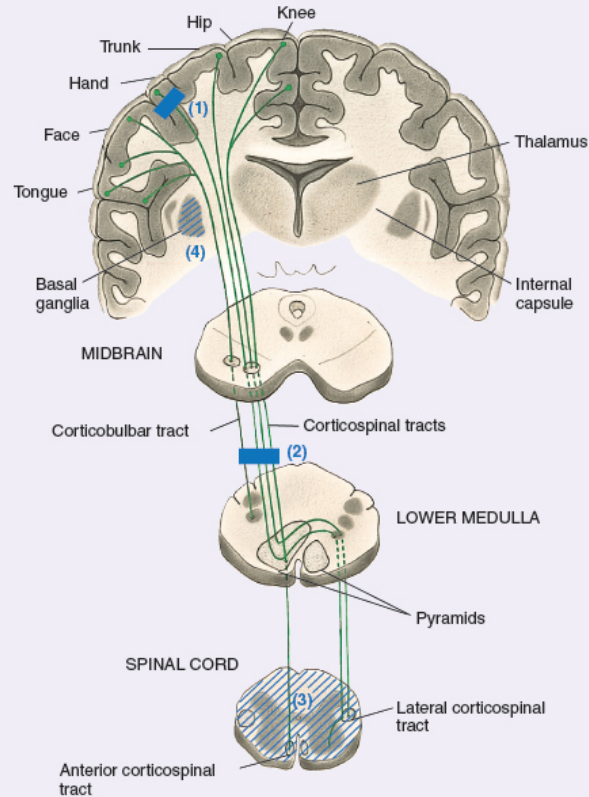

Typical Findings

Location of Lesion	Motor	Sensory	Deep Tendon Reflexes	Examples of Cause
Cerebral Cortex (1)	Chronic contralateral corticospinal-type weakness and spasticity; flexion is stronger than extension in the arm, plantar flexion is stronger than dorsiflexion in the foot, and the leg is externally rotated at the hip	Contralateral sensory loss in the face, limbs, and trunk on the same side as the motor deficits	↑	Cortical stroke
Brainstem (2)	Weakness and spasticity as above, plus CN deficits such as diplopia (from weakness of the extraocular muscles) and dysarthria	Variable depending on level of brainstem	↑	Brainstem stroke, MS plaque

Location of Lesion	Typical Findings			Examples of Cause
	Motor	Sensory	Deep Tendon Reflexes	
Spinal Cord (3)	Weakness and spasticity as above, but often affecting both sides (when cord damage is bilateral), causing paraparesis or quadriparesis depending on the level of injury	Dermatomal sensory deficit on the trunk on one or both sides at the level of the lesion, and sensory loss from tract damage below the level of the lesion	↑	Trauma, spinal cord tumor
Subcortical Gray Matter: Basal Ganglia (4)	Slowness of movement (bradykinesia), rigidity, and tremor	Sensation not affected	Normal or ↓	Parkinsonism
Cerebellar (not illustrated)	Hypotonia, ataxia, nystagmus, dysdiadochokinesis, and dysmetria	Sensation not affected	Normal or ↓	Cerebellar stroke, brain tumor

Typical Findings				
Location of Lesion	Motor	Sensory	Deep Tendon Reflexes	Examples of Cause
<div> </div>				
Anterior Horn Cell (1)	Weakness and atrophy in a segmental or focal pattern; fasciculations	Sensation intact	↓	Polio, amyotrophic lateral sclerosis
Spinal Roots and Nerves (2)	Weakness and atrophy in a root-innervated pattern; sometimes with fasciculations	Corresponding dermatomal sensory deficits	↓	Herniated cervical or lumbar disc
Peripheral Nerve—Mononeuropathy (3)	Weakness and atrophy in a peripheral nerve distribution; sometimes with fasciculations	Sensory loss in the pattern of that nerve	↓	Trauma, compression (e.g., carpal tunnel syndrome)
Peripheral Nerve—Polyneuropathy (4)	Weakness and atrophy more distal than proximal; sometimes with fasciculations	Sensory deficits, commonly in stocking-glove distribution	↓	Peripheral polyneuropathy of alcoholism, diabetes
Neuromuscular Junction (5)	Fatigability more than weakness	Sensation intact	Normal	Myasthenia gravis
Muscle (6)	Weakness usually more proximal than distal; no fasciculations	Sensation intact	Normal or ↓	Muscular dystrophy

Table 24-2. Disorders of Speech

Disorders of speech fall into three groups affecting: (1) phonation of the voice, (2) the articulation of words, and (3) the production and comprehension of language.

- *Aphonia* refers to a loss of voice that accompanies disease affecting the larynx or its nerve supply. *Dysphonia* refers to less severe impairment in the volume, quality, or pitch of the voice. For example, a person may be hoarse or only able to speak in a

whisper. Causes include laryngitis, laryngeal tumors, and unilateral vocal cord paralysis (CN X).

- *Dysarthria* refers to a defect in the muscular control of the speech apparatus (lips, tongue, palate, or pharynx). Words may be nasal, slurred, or indistinct, but the central symbolic aspect of language remains intact. Causes include motor lesions of the CNS or PNS, parkinsonism, and cerebellar disease.
- *Aphasia* refers to a disorder in producing or understanding language. It is often caused by lesions in the dominant cerebral hemisphere, usually the left.

Compared below are two common types of aphasia: (1) *Wernicke*, a fluent (receptive) aphasia, and (2) *Broca*, a nonfluent (or expressive) aphasia. There are other less common kinds of aphasia, which are distinguished by differing responses on the specific tests listed. Neurologic consultation is usually indicated.

	Wernicke Aphasia	Broca Aphasia
Qualities of Spontaneous Speech	Fluent; often rapid, voluble, and effortless. Inflection and articulation are good, but sentences lack meaning, and words are malformed (<i>paraphasias</i>) or invented (<i>neologisms</i>). The meaning of speech may be totally incomprehensible	Nonfluent; slow and broken, with few words and laborious effort. Inflection and articulation are impaired, but words are meaningful, with nouns, transitive verbs, and important adjectives. Small grammatical words are often dropped
Word Comprehension	Impaired	Fair to good
Repetition	Impaired	Impaired
Naming	Impaired	Impaired, though the patient recognizes objects
Reading Comprehension	Impaired	Fair to good
Writing	Impaired	Impaired
Location of Lesion	Posterior superior temporal lobe	Posterior inferior frontal lobe

Although it is important to recognize aphasia early in your encounter with a patient, integrate this information with your neurologic examination as you generate your differential diagnosis.

Table 24-3. Abnormalities of Gait and Posture



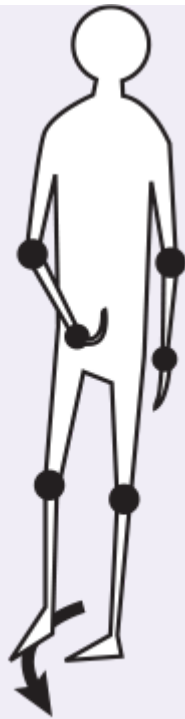

Spastic Hemiparesis

Spastic Hemiparesis

Seen in corticospinal tract lesions that cause poor control of flexor muscles during swing phase (for example, from stroke).

- Affected arm is flexed, immobile, and held close to the side, with elbow, wrists, and interphalangeal joints flexed.
- Affected leg extensors are spastic; ankles are plantar-flexed and inverted.
- Patients may drag toe, circle leg stiffly outward and forward (*circumduction*), or lean trunk to contralateral side to clear affected leg during walking.

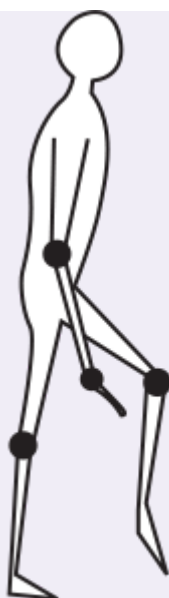

Steppage Gait

Scissors Gait

Seen in spinal cord disease, causing bilateral lower extremity spasticity, including adductor spasm.

- Gait is stiff. Patients advance each leg slowly, and the thighs tend to cross forward on each other at each step.
- Steps are short.
- Patients appear to be walking through water, and there may be compensating sway of the trunk away from the side of the advancing leg.
- Scissoring is seen in all spasticity disorders, most commonly cerebral palsy.



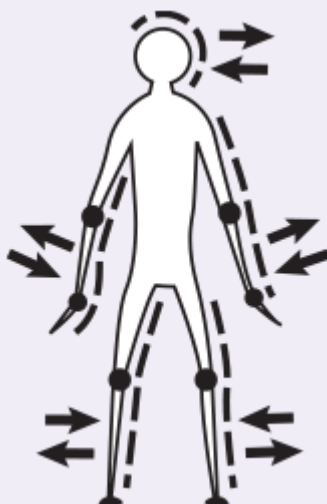

Steppage Gait

Seen in foot drop, usually secondary to peripheral nervous system disease.

- Patients either drag the feet or lift them high, with knees flexed, and bring them down with a slap onto the floor, appearing to be walking up stairs.
- Patients cannot walk on their heels.
- Gait may involve one or both legs.
- Tibialis anterior and toe extensors are weak.



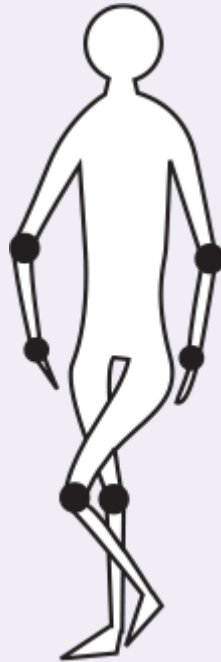

Parkinsonian Gait

Seen in the basal ganglia defects of Parkinson disease.

- Posture is stooped, with flexion of head, arms, hips, and knees.
- Patients are slow getting started.
- Steps are short and shuffling, with involuntary hastening (*festination*).
- Arm swings are decreased, and patients turn around stiffly—"all in one piece."
- Postural control is poor (*anteropulsion* or *retropulsion*).

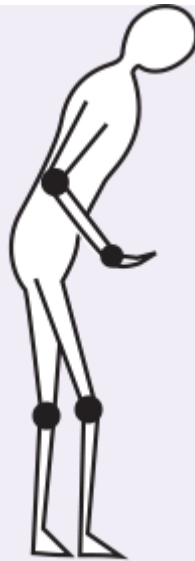

Parkinsonian Gait

Cerebellar Ataxia

Seen in disease of the cerebellum or associated tracts.

- Gait is staggering and unsteady, with feet wide apart and exaggerated difficulty on turns.
- Patients cannot stand steadily with feet together, whether eyes are open or closed.
- Other cerebellar signs are present such as dysmetria, nystagmus, and intention tremor.



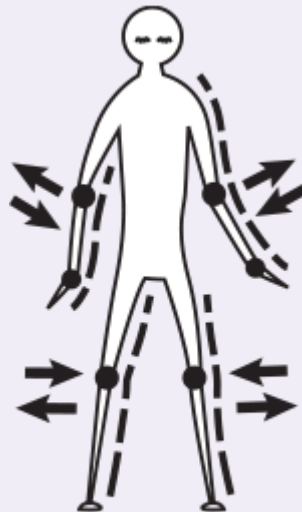

Sensory Ataxia

Sensory Ataxia

Seen in loss of position sense in the legs from polyneuropathy or posterior column damage.

- Gait is unsteady and wide based (with feet wide apart).
- Patients throw their feet forward and outward and bring them down, first on the heels and then on the toes, with a double tapping sound.
- Patients watch the ground for guidance when walking.
- With eyes closed, patients cannot stand steadily with feet together (positive Romberg sign), and the staggering gait worsens.

Table 24-4. Primary Headaches

Headaches are classified as *primary*, without underlying pathology, or *secondary*, with a serious underlying cause often warranting urgent attention. Secondary headaches are more likely to occur after age 50 with a sudden severe onset and should be ruled out before making the diagnosis of a primary headache.³ About 90% of headaches are primary headaches and fall into four categories: tension, migraine, cluster, and chronic daily headache. The features of tension, migraine, and cluster headaches are highlighted below. *Chronic daily headache* is not a diagnosis, but a category containing pre-existing headaches which have been transformed into more pronounced forms of migraines, chronic tension-type headaches, and medication-overuse headaches and last more than 15 days a month for more than 3 months.¹⁶ Risk factors include obesity, >1 headache a week, caffeine ingestion, overuse of headache medications >10 days a month such as analgesics, ergots, and triptans, and sleep and mood disorders.

	Tension	Migraines	Cluster
Process	Process unclear—possibly heightened CNS pain sensitivity. Involves pericranial muscle tenderness; etiology also unclear	Neuronal dysfunction, possibly of brainstem origin, involving low serotonin level, spreading cortical depression and trigeminovascular activation; types: with aura; without aura; variants	Process unclear—possibly hypothalamic then trigemino-autonomic activation
Lifetime Prevalence	Most common headache (40%); prevalence about 50%	10% of headaches; prevalence 18% of U.S. adults; affects ~15% of women, 6% of men	<1%, more common in men
Location	Usually bilateral; may be generalized or localized to the back of the head and upper neck or	Unilateral in ~70%; bifrontal or global in ~30%	Unilateral, usually behind or around the eye or temple

	to the frontotemporal area		
Quality and Severity	Steady; pressing or tightening; nonthrobbing pain; mild to moderate intensity	Throbbing or aching, pain, moderate to severe in intensity; preceded by aura in up to 30%	Sharp, continuous, intense; severe in intensity
Timing			
Onset	Gradual	Fairly rapid, reaching a peak in 1–2 hrs	Abrupt; peaks within minutes
Duration	30 min to 7 days	4–72 hrs	15 min to 3 hrs
Course	Episodic; may be chronic	Recurrent—usually monthly, but weekly in ~10%; peak incidence early to mid-adolescence	Episodic, clustered in time, with several each day for 4–8 wks and then relief for 6–12 mo
Associated Symptoms	Sometimes photophobia, phonophobia; scalp tenderness; nausea absent	Prodrome: nausea, vomiting, photophobia, phonophobia; aura in 30%; either visual (flickering, zig-zagging lines), or motor (paresthesias of hand, arm, or face, or language dysfunction)	Unilateral autonomic symptoms: lacrimation, rhinorrhea, miosis, ptosis, eyelid edema, conjunctival infection
Triggers/Factors That Aggravate or Provoke	Sustained muscle tension, as in driving or typing; stress; sleep disturbances	Alcohol, certain foods, or stress may provoke; also menses, high altitude; aggravated by noise and bright light	During attack, sensitivity to alcohol may increase
Factors That Relieve	Possibly massage, relaxation	Quiet, dark room; sleep; sometimes transient relief from pressure on the involved artery	
<p>Sources: Headache Classification Committee of the International Headache Society (IHS). <i>Cephalalgia</i>. 2013;33(9):629–808; Lipton RB et al. <i>Neurology</i>. 2004;63:427; Sun-Edelstein C et al. <i>Cephalalgia</i>. 2009;29:445; Lipton RB et al. <i>Headache</i>. 2001;41:646; Fumal A, Schoenen J. <i>Lancet Neurol</i>. 2008;7:70; Nesbitt AD, Goadsby PJ. <i>BMJ</i>. 2012;344:e2407.</p>			

Table 24-5. Secondary Headaches and Cranial Neuralgias

Type	Process	Location	Quality and Severity	Timing			Associated Symptoms	Factors That Aggravate or Provoke	Factors That Relieve
				Onset	Duration	Course			
Secondary Headaches <i>Analgesic Rebound</i>	Withdrawal of medication	Previous headache pattern	Variable	Variable	Depends on prior headache pattern	Depends on frequency of "mini-withdrawals"	Depends on prior headache pattern	Fever, carbon monoxide, hypoxia, withdrawal of caffeine, other headache triggers	Depends on cause
<i>Headaches from Eye Disorders</i> ■ <i>Errors of Refraction (farsightedness and astigmatism, but not nearsightedness)</i>	Probably the sustained contraction of the extraocular muscles, and possibly of the frontal, temporal, and occipital muscles	Around and over the eyes; may radiate to the occipital area	Steady, aching, dull	Gradual	Variable	Variable	Eye fatigue, "sandy" sensations in eyes, redness of conjunctiva	Prolonged use of the eyes, particularly for close work	Rest of the eyes
■ <i>Acute Glaucoma</i>	Sudden increase in intraocular pressure (see p. 357)	Pain in and around one eye	Steady, aching, often severe	Often rapid	Variable, may depend on treatment	Variable, may depend on treatment	Blurred vision, nausea and vomiting; halos around lights, reddening of eye	Sometimes provoked by mydriatic drops	
<i>Headache from Sinusitis</i>	Mucosal inflammation of the paranasal sinuses	Usually frontal sinuses above the eyes or over the maxillary sinus	Aching or throbbing, severity variable; consider possible migraine	Variable	Often daily several hours at a time, persisting until treatment	Often daily in a repetitive pattern	Local tenderness, nasal congestion, discharge, and fever	May be aggravated by coughing, sneezing, or jarring the head	Nasal decongestants, antibiotics
<i>Meningitis</i>	Viral or bacterial infection of the meninges surrounding the brain and spinal cord	Generalized	Steady or throbbing, very severe	Fairly rapid, usually <24 hrs; may be sudden onset	Variable, usually days	Viral: usually <1 wk; bacterial: persistent until treatment	Fever, stiff neck, photophobia, change in mental status	—	Immediate antibiotics until diagnosis of bacterial or viral
<i>Subarachnoid Hemorrhage— "Thunderclap Headache"</i>	Bleeding from a ruptured cerebral saccular aneurysm; rarely from AV malformation, mycotic aneurysm	Generalized	Very severe, "the worst of my life"	Sudden onset; can be less than a minute	Variable, usually days	Varies according to presenting severity and level of consciousness; worst if initial coma	Nausea, vomiting, loss of consciousness, neck pain. Possible prior neck symptoms from "sentinel leaks"	Rebleeding, ↑ intracranial pressure, cerebral edema	Subspecialty treatments
<i>Brain Tumor</i>	Mass lesion causing displacement of or traction on pain-sensitive arteries and veins or pressure on nerves	Variable, including lobes of brain, cerebellum, brainstem	Aching, steady, dull pain worse on awakening the better after several hours	Variable	Often brief; depends on location and rate of growth	Intermittent but may progress in intensity over a period of days	Seizures, hemiparesis, field cuts, personality changes. Also nausea, vomiting, vision change, gait change	May be aggravated by coughing, sneezing, or sudden movements of the head	Subspecialty treatments
<i>Giant Cell (Temporal) Arteritis</i>	Transmural lymphocytic vasculitis often involving multinucleated giant cells that disrupts the internal elastic lamina of large-caliber arteries	Localized near the involved artery, most often the temporal artery in those > age 50, women > men (2:1 ratio)	Throbbing, generalized, persistent; often severe	Gradual or rapid	Variable	Recurrent or persistent over weeks to months	Tenderness over temporal artery, adjacent scalp; fever (in ~50%), fatigue, weight loss; new headache (~60%), jaw claudication (~50%), visual loss or blindness (~15%–20%), polymyalgia rheumatica (~50%)	Movement of neck and shoulders	Often steroids
<i>Postconcussion Headache</i>	Follows mild acceleration–deceleration traumatic brain injury. May involve axonal, cerebrovascular autoregulatory, neurochemical injury	Often but not always localized to the injured area	Dull, aching, constant; may have features of tension and migraine headaches	Within 7 days of the injury up to 3 mo	Weeks to up to a year	Tends to diminish over time	Drowsiness, poor concentration, confusion, memory loss, blurred vision, dizziness, irritability, restlessness, fatigue	Mental and physical exertion, straining, stooping, emotional excitement, alcohol	Rest; medication
Cranial Neuralgias <i>Trigeminal Neuralgia (CN V)</i>	Vascular compression of CN V, usually near entry to pons leading to focal demyelination, aberrant discharge. 10% with causative intracranial lesion	Cheek, jaws, lips, or gums; trigeminal nerve divisions 2 and 3 > 1	Shocklike, stabbing, burning; severe	Abrupt, paroxysmal	Each jab lasts seconds but recurs at intervals of seconds or minutes	May recur daily for weeks to months then resolve; can be chronic progressive.	Exhaustion from recurrent pain	Touching certain areas of the lower face or mouth; chewing, talking, brushing teeth	Medication; neurovascular decompression

Note: Blanks appear in this table when the categories are not applicable or not usually helpful in assessing the problem.
Sources: Headache Classification Committee of the International Headache Society (IHS). *Cephalalgia*. 2013;33(9):629–808; Schwedt TJ et al. *Lancet Neurol*. 2006;5:621; Van de Beek D et al. *N Engl J Med*. 2004;351:1849; Salvatini C et al. *Lancet*. 2008;372:234; Smetana GW, Shmerling RH. *JAMA*. 2002;287:92; Ropper AH, Gorson KC. *N Engl J Med*. 2007;356:166; American College of Physicians. *Neurology—MKSAP 16*. Philadelphia.

Table 24-6. Types of Stroke

Assessment of stroke requires careful history taking and a detailed physical examination, and should focus on three fundamental questions: **What brain area and related vascular territory explain the patient's findings? Is the stroke ischemic or hemorrhagic? If ischemic, is the mechanism thrombosis or embolus?** Stroke is a medical emergency, and timing is of the essence. Answers to these questions are critical to patient outcomes and use of antithrombotic therapies.

In *acute ischemic stroke*, ischemic brain injury begins with a central core of very low perfusion and often irreversible cell death. This core is surrounded by an *ischemic penumbra* of metabolically disturbed cells that are still potentially viable, depending on the restoration of blood flow and duration of ischemia. Because most irreversible damage occurs in the first 3–6 hrs after onset of symptoms, achieving reperfusion as early as possible provides the best outcomes, with recovery in up to 50% of patients treated within 3 hrs in some studies.

Clinician performance in diagnosing stroke improves with training and experience. Understanding the pathophysiology of stroke takes dedication, expert supervision to improve techniques of neurologic examination, and perseverance. *This brief overview is intended to prompt further study and practice.* Accuracy in clinical examination is achievable, and more important than ever in determining patient therapy.^{53,55,56,101} Turn to pp. 529–532 and review the discussion of stroke risk factors and primary prevention.

Clinical Features and Vascular Territories of Stroke

Clinical Finding	Vascular Territory	Additional Comments
Contralateral leg weakness	<i>Anterior circulation</i> —anterior cerebral artery (ACA)	The internal carotid arteries supply the anterior circulation, providing blood flow to the anterior and middle cerebral arteries
Contralateral face, arm > leg weakness, sensory loss, visual field loss, apraxia, aphasia (left MCA), or neglect (right MCA)	<i>Anterior circulation</i> —middle cerebral artery (MCA)	Largest vascular bed for stroke, so most common territory affected
Contralateral motor or sensory deficit without cortical signs (such as aphasia or neglect)	<i>Subcortical circulation</i> ^a —lenticulostriate deep-penetrating branches of MCA	Small vessel subcortical <i>lacunar infarcts</i> in internal capsule, thalamus, or brainstem. Five classical syndromes are seen: pure motor stroke (hemiplegia/hemiparesis), pure sensory stroke (hemianesthesia), ataxic hemiparesis, clumsy-hand/dysarthria syndrome, and mixed sensorimotor stroke
Contralateral visual field loss	<i>Posterior circulation</i> —posterior cerebral artery (PCA)	The paired vertebral arteries join to form the basilar artery, which supplies the posterior circulation. Bilateral PCA infarction causes cortical blindness but preserved pupillary light reaction.
Dysphagia, dysarthria, tongue/palate deviation, and/or ataxia with crossed	<i>Posterior circulation</i> —Vertebral or basilar artery branches	

sensory/motor deficits (=
ipsilateral face with
contralateral body)

supplying the
brainstem

Oculomotor deficits and/or
ataxia with crossed
sensory/motor deficits

Posterior circulation
—basilar artery

Complete basilar artery occlusion
—“locked-in syndrome” with intact
consciousness but with inability to
speak and quadriplegia



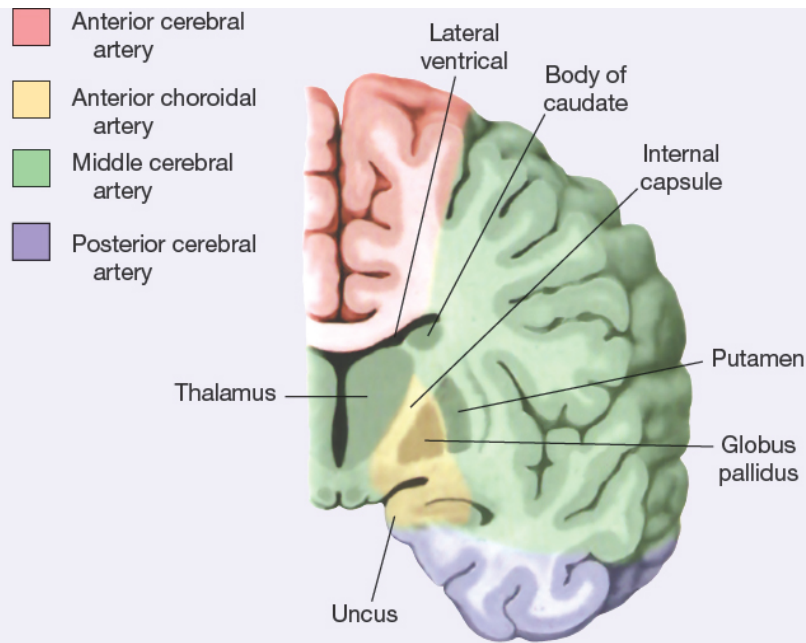

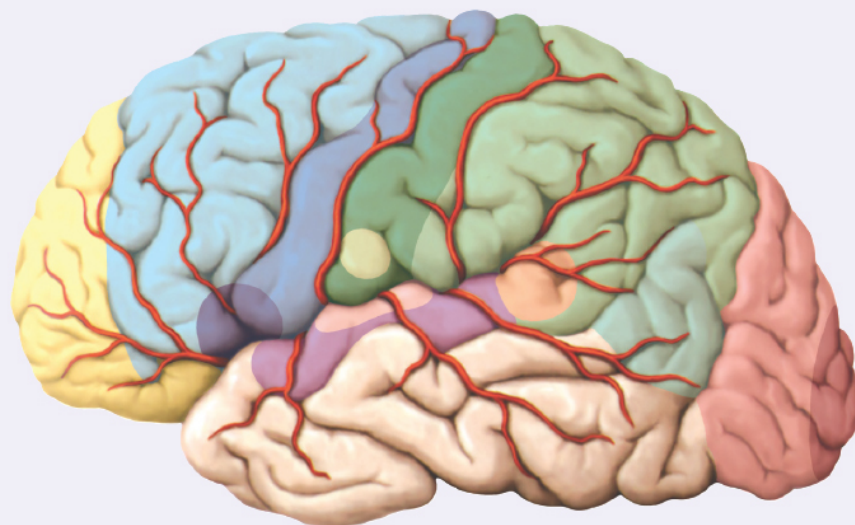

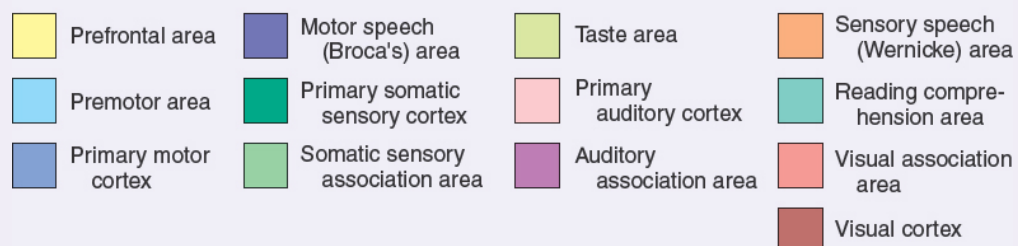

^aLearn to differentiate cortical from subcortical involvement. *Subcortical or lacunar syndromes* do not affect higher cognitive function, language, or visual fields.

Source: Reproduced with permission from Medical Knowledge Self-Assessment Program, 14th edition (MKSAP 14), Neurology. Philadelphia, PA: American College of Physicians; 2006:52–68. Copyright 2006, American College of Physicians.

Table 24-7. Seizure Disorders

Seizures were reclassified in 2010 as *focal* or *generalized* to better reflect current medical science. Underlying causes should be identified as genetic, structural/metabolic, or unknown. The complexities of the reclassification scheme are best explored by turning to the report of the International League Against Epilepsy (ILAE) Commission on Classification and Terminology, 2005–2009 and to more detailed references. This table presents only basic concepts from the ILAE report.

Focal Seizures

Focal seizures “are conceptualized as originating within networks limited to *one hemisphere*.”

- They may be discretely localized or more widely distributed.
- Focal seizures may originate in subcortical structures.
- For each seizure type, ictal onset is *consistent* from one seizure to another, with preferential propagation patterns that can involve the contralateral hemisphere. In some cases, however, there is more than one network, and more than one seizure type, but each individual seizure type has a consistent site of onset.”
- The distinction between simple partial and partial complex is eliminated, but clinicians are urged to recognize and describe “impairment of consciousness/awareness or other dyscognitive features, localization, and progression of ictal events.”

Type	Clinical Manifestations	Postictal State
<i>Focal Seizures without Impairment of Consciousness</i>		
With observable motor and autonomic symptoms		
■ Jacksonian	Tonic then clonic movements that start unilaterally in the hand, foot, or face and spread to other body parts on the same side	Normal consciousness
■ Other motor	Turning of the head and eyes to one side, or tonic and clonic movements of an arm or leg without the Jacksonian spread	Normal consciousness
■ With autonomic symptoms	A “funny feeling” in the epigastrium, nausea, pallor, flushing, lightheadedness	Normal consciousness

With subjective sensory or psychic phenomena	Numbness, tingling; simple visual, auditory, or olfactory hallucinations such as flashing lights, buzzing, or odors	Normal consciousness
	Anxiety or fear; feelings of familiarity (déjà vu) or unreality; dreamy states; fear or rage; flashback experiences; more complex hallucinations	Normal consciousness
Focal Seizures with Impairment of Consciousness	The seizure may or may not start with the autonomic or psychic symptoms outlined above; consciousness is impaired, and the person appears confused. Automatisms include automatic motor behaviors such as chewing, smacking the lips, walking about, and unbuttoning clothes; also more complicated and skilled behaviors such as driving a car.	The patient may remember initial autonomic or psychic symptoms (which are then termed an <i>aura</i>), but is amnesic for the rest of the seizure. Temporary confusion and headache may occur.
Focal Seizures That Become Generalized	Partial seizures that become generalized resemble tonic-clonic seizures (see next page); the patient may not recall the focal onset.	As in a tonic-clonic seizure, described on the next page; two attributes indicate a partial seizure that has become generalized: (1) the recollection of an <i>aura</i> , and (2) a <i>unilateral</i> neurologic deficit during the postictal period.

Generalized Seizures and Nonepileptic Seizures

Generalized seizures “are conceptualized as originating at some point within, and rapidly engaging, bilaterally distributed networks . . . that include cortical and subcortical structures, but do not necessarily include the entire cortex . . .”

- The location and lateralization are *not consistent* from one seizure to another.
- Generalized seizures can be asymmetric.
- They may begin with body movements, impaired consciousness, or both.
- If onset of tonic-clonic seizures begins after age 30 yrs, suspect either a partial seizure that has become generalized or a generalized seizure caused by a toxic or metabolic disorder.

Toxic and metabolic causes include withdrawal from alcohol or other sedative drugs, uremia, hypoglycemia, hyperglycemia, hyponatremia, drug toxicity, and bacterial meningitis.

Problem	Clinical Manifestations	Postictal (<i>Postseizure</i>) State
---------	-------------------------	--

Generalized Seizures

Tonic–Clonic (Grand Mal)^a	The patient loses consciousness suddenly, sometimes with a cry, and the body stiffens into tonic extensor rigidity. Breathing stops, and the patient becomes cyanotic. A clonic phase of rhythmic muscular contraction follows. Breathing resumes and is often noisy, with excessive salivation. Injury, tongue biting, and urinary incontinence may occur.	Confusion, drowsiness, fatigue, headache, muscular aching, and sometimes the temporary persistence of bilateral neurologic deficits such as hyperactive reflexes and Babinski responses. The patient is amnesic about the seizure and aura.
Absence	A sudden brief lapse of consciousness, with momentary blinking, staring, or movements of the lips and hands but no falling. Two subtypes are: <i>typical absence</i> —lasts <10 sec and stops abruptly; <i>atypical absence</i> —may last >10 sec	No aura recalled. In typical absence, a prompt return to normal; in atypical absence, some postictal confusion
Myoclonic	Sudden, brief, rapid jerks, involving the trunk or limbs. Myoclonus has many potential causes, however, and is not always caused by seizure	Variable
Myoclonic Atonic (Drop Attack)	Sudden loss of consciousness with falling but no movements. Injury may occur	Either a prompt return to normal or a brief period of confusion
Nonepileptic Seizures (previously called pseudoseizures)		
May mimic seizures but are due to a conversion disorder (termed “Functional Neurologic Symptom Disorder” in <i>DSM-5</i>)	The movements may be complex and often do not follow a neuroanatomic pattern. Can sometimes be difficult to distinguish from epileptic seizure without EEG. It is not uncommon for a patient to have both epileptic and nonepileptic seizures.	Variable

^a*Febrile convulsions* that resemble brief tonic–clonic seizures occur in infants and young children. They are usually benign but may also be the first manifestation of a seizure disorder.

Source: Adapted from Berg AT et al. *Epilepsia*. 2010;51(4):676–685. Copyright © 2010 International League Against Epilepsy. Reprinted by permission of John Wiley & Sons, Inc.

Table 24-8. Tremors and Involuntary Movements

Tremors

Tremors are rhythmic oscillatory movements, which may be roughly subdivided into three groups: resting (or static) tremors, postural tremors, and intention tremors.



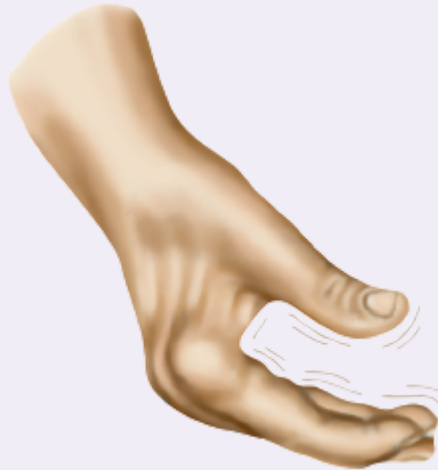

Resting (Static) Tremors

These tremors are most prominent at rest and may decrease or disappear with voluntary movement. Illustrated is the common relatively slow, fine pill-rolling tremor of parkinsonism, about 5/sec.



Postural Tremors

These tremors appear when the affected part is actively maintaining a posture. Examples include the fine rapid tremor of hyperthyroidism, the tremors of anxiety and fatigue, and benign essential (and often familial) tremor.

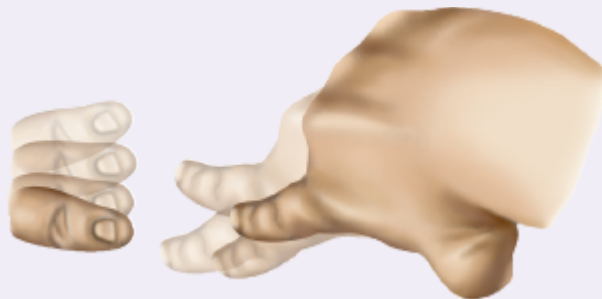

Intention Tremors

Intention tremors, absent at rest, appear with movement and get worse as the limb approaches the target. Seen in disorders affecting the cerebellum or its related tracts, such

as multiple sclerosis or stroke.

Involuntary Movements



Oral-Facial Dyskinesias

Oral-facial dyskinesias are arrhythmic, repetitive, bizarre movements that chiefly involve the face, mouth, jaw, and tongue: grimacing, pursing of the lips, protrusions of the tongue, opening and closing of the mouth, and deviations of the jaw. The limbs and trunk are involved less often. These movements may be a late complication of antipsychotic or antiemetic drugs such as phenothiazines, termed *tardive* (late) dyskinesias. They also occur in long-standing psychoses, in some older adults, and in some edentulous persons.



Tics

Tics are brief, repetitive, stereotyped, coordinated movements occurring at irregular intervals. Examples include repetitive winking, grimacing, and shoulder shrugging. Causes include Tourette syndrome and late effects of drugs such as phenothiazines.



Dystonia

Dystonia causes irregular movements resembling athetosis or tremor. These are often accompanied by abnormal postures that limit voluntary movement and can at times be painful. Examples include writer's cramp, blepharospasm, and as illustrated, spasmodic torticollis.



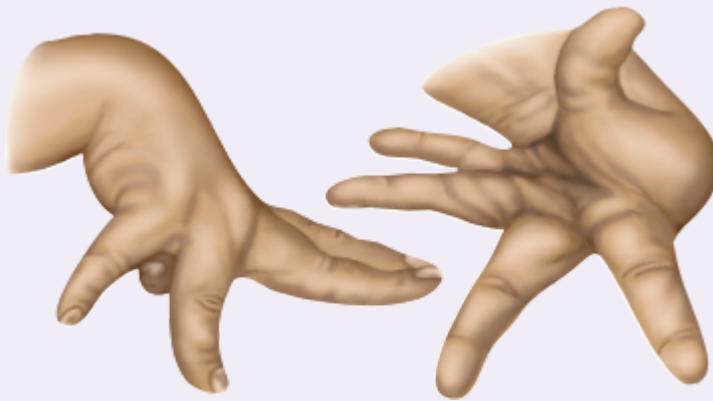

Athetosis

Athetoid movements are slower and more twisting and writhing than choreiform movements and have a larger amplitude. They most commonly involve the face and the distal extremities. Athetosis is often associated with spasticity. Causes include cerebral palsy.



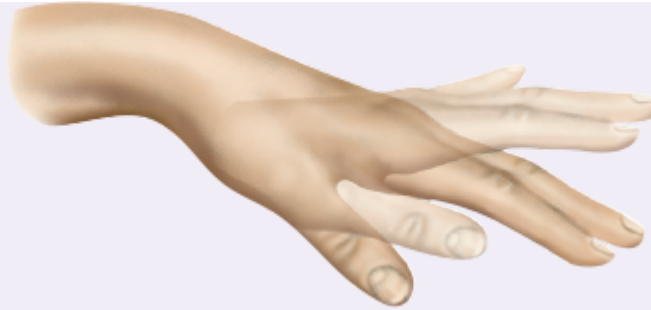

Chorea

Choreiform movements are brief, rapid, jerky, irregular, and unpredictable. They occur at rest or interrupt normal coordinated movements. Unlike tics, they seldom repeat themselves. The face, head, lower arms, and hands are often involved. Causes include Sydenham chorea (with rheumatic fever) and Huntington disease.

Table 24-9. Nystagmus

Nystagmus is a rhythmic oscillation of the eyes, analogous to a tremor in other parts of the body. It has multiple causes, including impairment of vision in early life, disorders of the labyrinth and the cerebellar system, and drug toxicity. Nystagmus occurs normally when a person watches a rapidly moving object (e.g., a passing train). Study the three characteristics of nystagmus described in this table so that you can correctly identify the type of nystagmus. Then refer to textbooks of neurology for differential diagnoses.

Direction of Gaze in which Nystagmus Appears

Example: Nystagmus on Right Lateral Gaze

Nystagmus Present (Right Lateral Gaze)



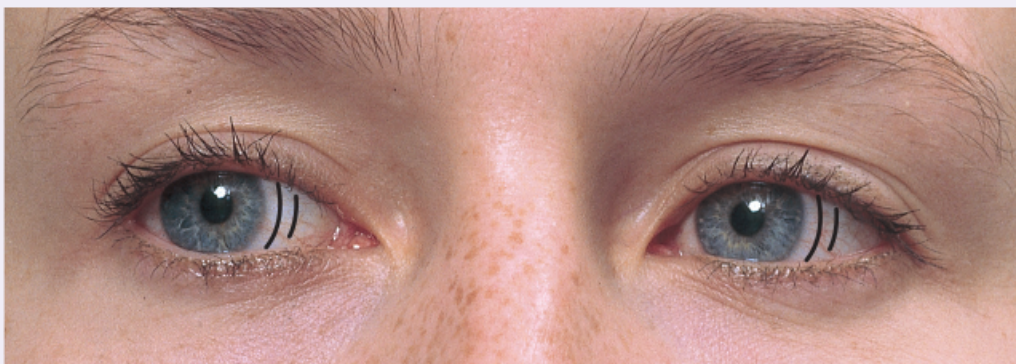

Although nystagmus may be present in all directions of gaze, it may appear or become accentuated only on deviation of the eyes (e.g., to the side or upward). On extreme lateral gaze, the normal person may show a few beats resembling nystagmus. Avoid making

assessments in such extreme positions and *observe for nystagmus only within the field of full binocular vision*.

Nystagmus Not Present (Left Lateral Gaze)



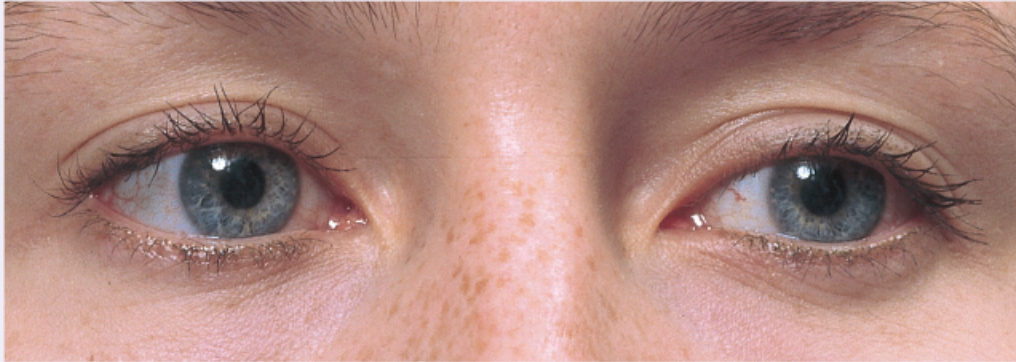

Direction of the Quick and Slow Phases

Example: Left-Beating Nystagmus—a Quick Jerk to the Left in Each Eye, then a Slow Drift to the Right



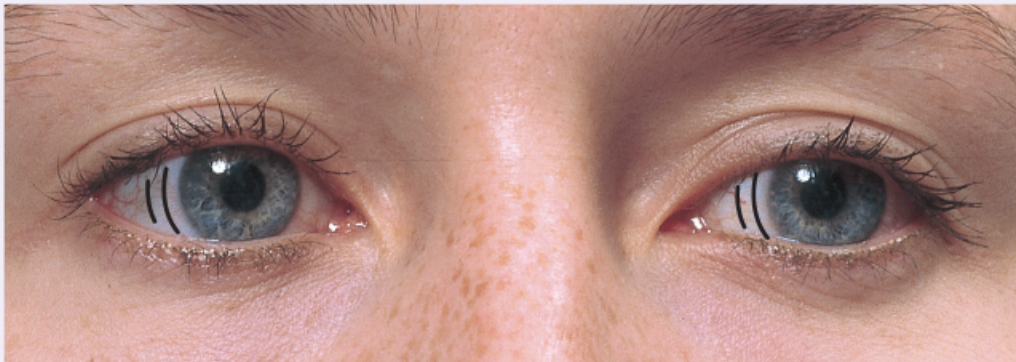

Nystagmus usually has both slow and fast movements but is defined by its fast phase. For example, if the eyes jerk quickly to the patient's left and drift back slowly to the right, the patient is said to have *left-beating nystagmus*. Occasionally, nystagmus consists only of coarse oscillations without quick and slow components, described as *pendular*.

Plane of the Movements

Horizontal Nystagmus



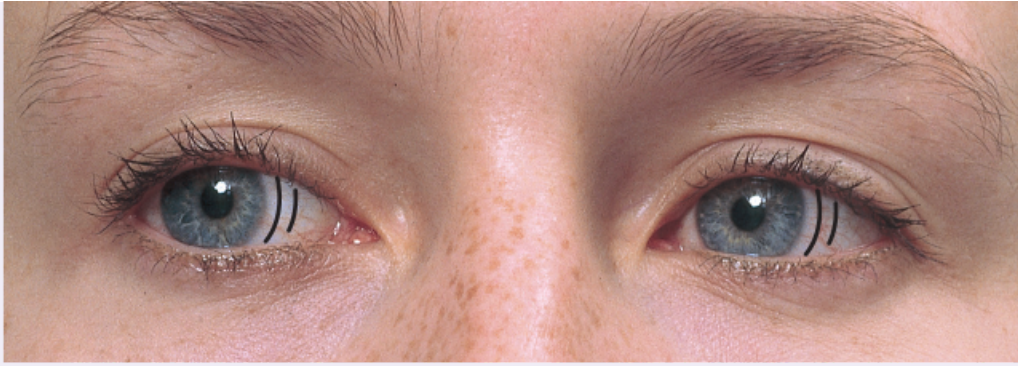

The movement of nystagmus may occur in one or more planes, namely horizontal, vertical, or rotary. It is the plane of the movements, not the direction of the gaze, that defines this variable.

Vertical Nystagmus



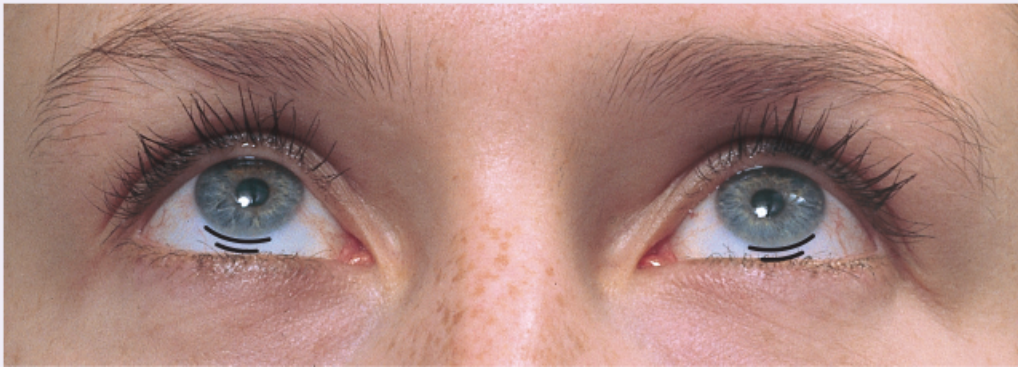

Rotary Nystagmus



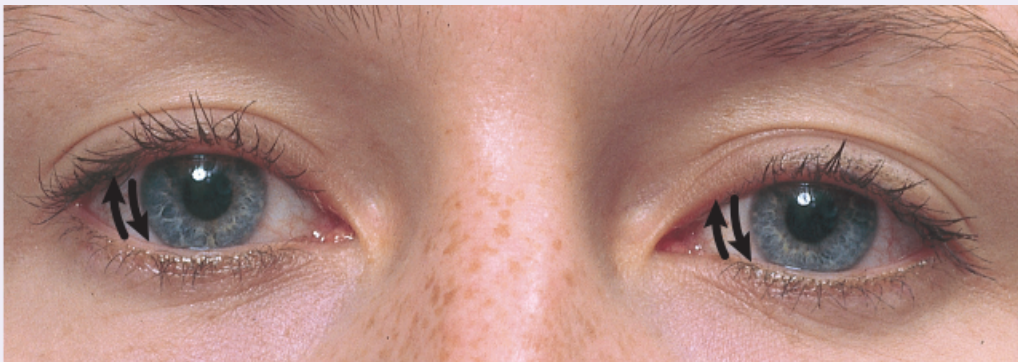

Table 24-10. Types of Facial Paralysis

Facial weakness or paralysis may result from either (1) a peripheral lesion of CN VII, the facial nerve, anywhere from its origin in the pons to its periphery in the face, or (2) a central lesion involving the upper motor neuron system between the cortex and the pons. A peripheral lesion of CN VII, exemplified here by a Bell palsy, is compared with a central lesion, exemplified by a left hemispheric cerebral infarction. These can be distinguished by their different effects on the upper portion of the face.

The lower portion of the face is normally controlled by upper motor neurons located on only one side of the cortex—the opposite side. *Left hemispheric damage to these pathways, as in stroke, weakens the right lower face.* The upper face, however, is controlled by pathways from both sides of the cortex. Even though the upper motor neurons on the left are destroyed, others on the right remain, and the right upper face continues to function fairly well.

CN VII—Peripheral Lesion

Peripheral nerve damage to CN VII paralyzes the entire right side of the face, including the forehead.

CN VII—Central Lesion

Central nerve damage to CN VII paralyzes the lower face but cortical innervation to the forehead is preserved.



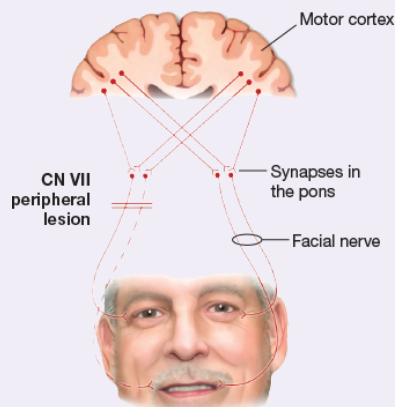

Closing Eyes

Eye does not close; eyeball rolls up

Flat nasolabial fold

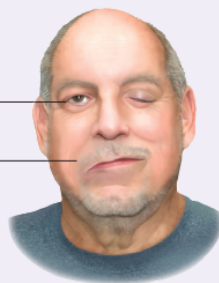

Raising Eyebrows

Forehead not wrinkled; eyebrow not raised

Smiling

Paralysis of lower face

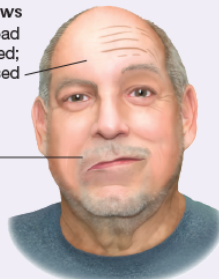

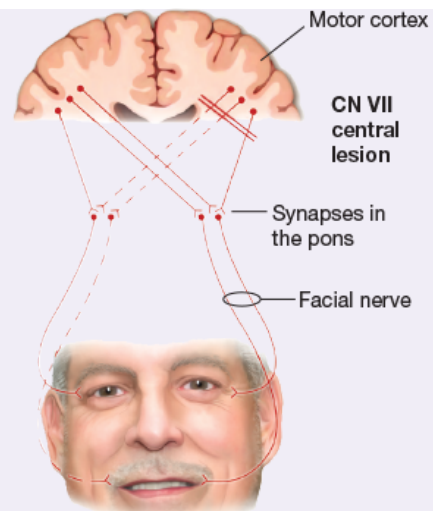

Closing Eyes

Eye closes;
perhaps with
slight weakness

Flat nasolabial
fold



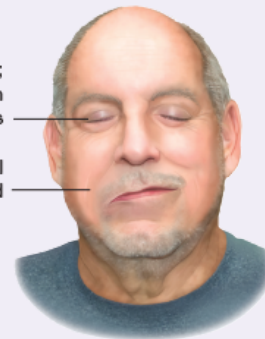

Raising Eyebrows

Forehead wrinkled;
eyebrow raised

Smiling

Paralysis of
lower face

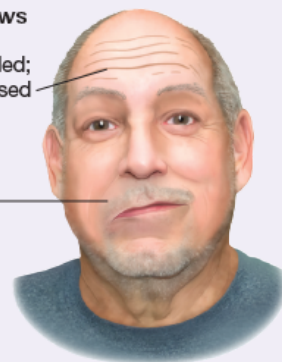

Table 24-11. Abnormal Body Postures



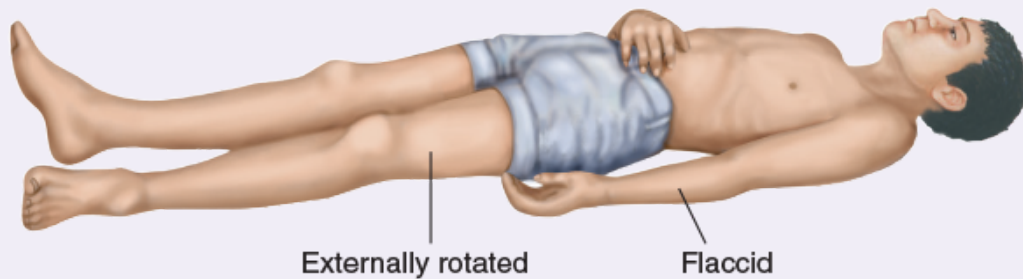

Hemiplegia (Early)

Sudden unilateral brain damage involving the corticospinal tract may produce a *hemiplegia* (one-sided paralysis), which is flaccid early in its course. Spasticity will develop later (see below). The paralyzed arm and leg are slack. They fall loosely and without tone when raised and dropped to the bed. Spontaneous movements or responses to noxious stimuli are limited to the opposite side. The leg may lie externally rotated. One side of the lower face may be paralyzed, and that cheek puffs out on expiration.



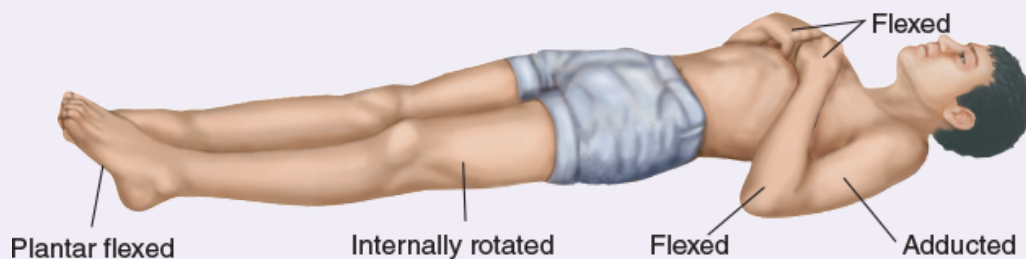

Decorticate Rigidity (Abnormal Flexor Response)

In *decorticate rigidity*, the upper arms are flexed tight to the sides with elbows, wrists, and fingers flexed. The legs are extended and internally rotated. The feet are plantar flexed. When seen bilaterally in a comatose patient, this implies a destructive lesion affecting the corticospinal tracts within or very near the cerebral hemispheres. This posture can also be seen unilaterally in a patient in the chronic recovery phase after a lesion of the corticospinal tract (chronic spastic hemiplegia), for example after stroke.



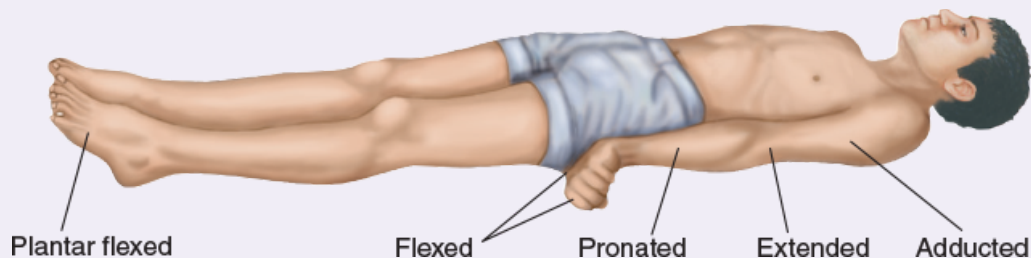

Decerebrate Rigidity (Abnormal Extensor Response)

In *decerebrate rigidity*, the jaws are clenched, and the neck is extended. The arms are adducted and stiffly extended at the elbows, with forearms pronated, wrists and fingers flexed. The legs are stiffly extended at the knees, with the feet plantar flexed. This posture may occur spontaneously or only in response to external stimuli such as light, noise, or

pain. It is caused by a lesion in the diencephalon, midbrain, or pons, although may also arise from severe metabolic disorders such as hypoxia or hypoglycemia.

Table 24-12. Disorders of Muscle Tone

	Spasticity	Rigidity	Flaccidity (or Hypotonia)	Paratonia
Location of Lesion	Upper motor neuron or corticospinal tract systems	Basal ganglia system	Lower motor neuron system at any point from the anterior horn cell to the peripheral nerves, and in cerebellar disease	Both hemispheres, usually in the frontal lobes
Description	Increased muscle tone (<i>hypertonia</i>) is rate dependent. Tone increases when passive movement is rapid, and decreases when passive movement is slow. Tone is also greater at the extremes of the movement arc. During rapid passive movement, initial hypertonia may give way suddenly as the limb relaxes. This spastic “catch” and relaxation is known as “clasp-knife” resistance.	Increased resistance that persists throughout the movement arc, independent of rate of movement, is called <i>lead-pipe rigidity</i> . During flexion and extension of the wrist or forearm, a superimposed ratchet-like jerkiness is called <i>cogwheel rigidity</i> and can be due to underlying tremor.	Loss of muscle tone (<i>hypotonia</i>) causes the limb to be loose or floppy. The affected limbs may be hyperextensible or even flail-like. Flaccid muscles are often weak.	Sudden, irregular changes in tone accompany passive range of motion. Sudden loss of tone that increases the ease of motion is called <i>facilitatory paratonia</i> , or <i>mitgehen</i> (moving with). Sudden increase in tone making motion more difficult is called <i>oppositional paratonia</i> , or <i>gegenhalten</i> (holding against).
Common Cause	Stroke, especially late or chronic stage	Parkinsonism	Guillain-Barré syndrome; also initial phase of spinal cord injury (spinal shock) or stroke	Dementia

Table 24-13. Glasgow Coma Scale

Activity	Score
----------	-------

Eye Opening

None	1 = Even to supraorbital pressure	
To pain	2 = Pain from sternum/limb/supraorbital pressure	
To speech	3 = Nonspecific response, not necessarily to command	
Spontaneous	4 = Eyes open, not necessarily aware	_____

Motor Response

None	1 = To any pain; limbs remain flaccid	
Extension	2 = Shoulder adducted and shoulder and forearm internally rotated	
Flexor response	3 = Withdrawal response or assumption of hemiplegic posture	
Withdrawal	4 = Arm withdraws to pain, shoulder abducts	
Localizes pain	5 = Arm attempts to remove supraorbital/chest pressure	
Obeys commands	6 = Follows simple commands	_____

Verbal Response

None	1 = No verbalization of any type	
Incomprehensible	2 = Moans/groans, no speech	
Inappropriate	3 = Intelligible, no sustained sentences	
Confused	4 = Converses but confused, disoriented	
Oriented	5 = Converses and is oriented	_____

TOTAL (3–15)*

***Interpretation:** Patients with scores of 3–8 usually are considered to be in a coma.

Source: Reprinted from Teasdale G, Jennett B. *Lancet*. 1974;304(7872):81–84. Copyright © 1974 Elsevier. With permission.

Table 24-14. Metabolic and Structural Coma

Although there are many causes of coma, most can be classified as either *structural* or *metabolic*. Findings vary widely in individual patients; the features listed are general guidelines rather than strict diagnostic criteria. Remember that *mental* disorders may mimic coma.

	Toxic—Metabolic	Structural
Pathophysiology	Arousal centers poisoned or critical substrates depleted	Lesion destroys or compresses brainstem arousal areas, either directly or secondary to more distant expanding mass lesions
Clinical Features		
<ul style="list-style-type: none"> Respiratory pattern 	<p>If regular, may be normal or hyperventilation</p> <p>If irregular, usually Cheyne–Stokes</p>	<p>Irregular, especially Cheyne–Stokes or ataxic breathing</p> <p>Also with selected stereotypical patterns like “apneustic” respiration (peak inspiratory arrest) or central hyperventilation</p>
<ul style="list-style-type: none"> Pupillary size and reaction 	<p>Equal, reactive to light. If <i>pinpoint</i> from opiates or cholinergics, you may need a magnifying glass to see the reaction</p> <p>May be unreactive if <i>fixed and dilated</i> from anticholinergics or hypothermia</p>	<p>Unequal or unreactive to light (fixed)</p> <p><i>Midposition, fixed</i>—suggests midbrain compression</p> <p><i>Dilated, fixed</i>—suggests compression of CN III from herniation</p>
<ul style="list-style-type: none"> Level of consciousness 	Changes <i>after</i> pupils change	Changes <i>before</i> pupils change
Examples of Cause	Uremia, liver failure, hyperglycemia, hypoglycemia, alcohol, drugs, hypothyroidism, anoxia, ischemia, meningitis, encephalitis, hyperthermia, hypothermia	Epidural, subdural, or intracerebral hemorrhage; large cerebral infarction; tumor, abscess; brainstem infarct, tumor, or hemorrhage; cerebellar infarct, hemorrhage, tumor, or abscess

Table 24-15. Pupils in Comatose Patients

Pupillary size, equality, and light reactions are important signs in assessing the cause of coma and the region of the brain that is impaired. Keep in mind that unrelated pupillary abnormalities may precede coma, for example from use of miotic drops for glaucoma or

mydriatic drops for viewing the ocular fundi (not recommended when assessing a comatose patient).



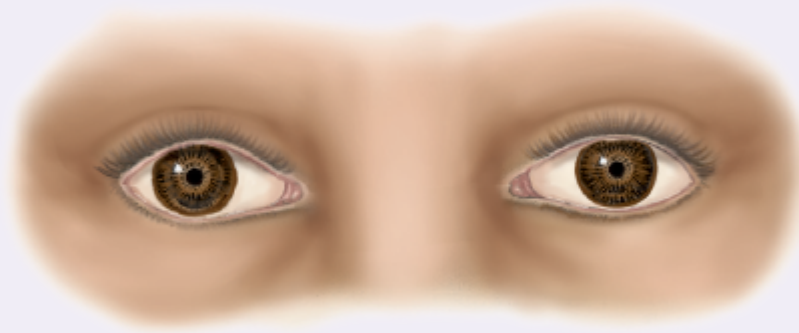

Small or Pinpoint Pupils

Bilaterally small pupils (1–2.5 mm) suggest damage to the sympathetic pathways in the hypothalamus, or metabolic encephalopathy, a diffuse failure of cerebral function that has many causes, including drugs. Light reactions are usually normal.

Pinpoint pupils (<1 mm) suggest a hemorrhage in the pons, or the effects of morphine, heroin, or other narcotics. The light reactions may be seen with a magnifying glass.



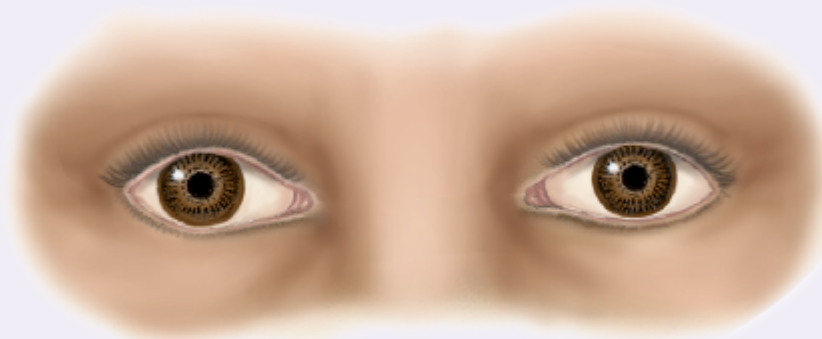

Large Pupils

Bilaterally fixed and dilated pupils may be due to severe anoxia and its sympathomimetic effects, as seen after cardiac arrest. They may also result from atropine-like agents, phenothiazines, or tricyclic antidepressants.

Bilaterally large reactive pupils may be due to cocaine, amphetamine, LSD, or other sympathetic nervous system agonists.



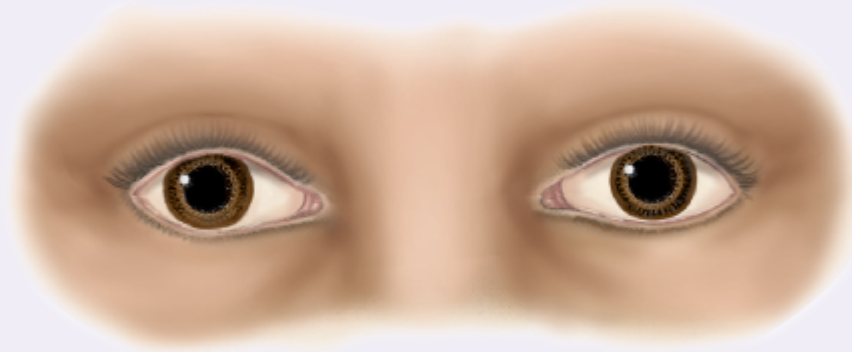

Midposition Fixed Pupils

Pupils that are in the *midposition* or *slightly dilated* (4–6 mm) and are *fixed to light* suggest structural damage in the midbrain.



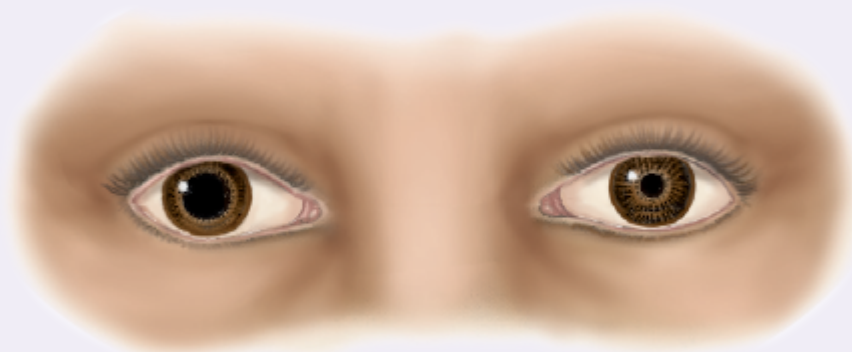

One Large Pupil

A pupil that is *fixed and dilated* warns of herniation of the temporal lobe, causing compression of the oculomotor nerve (CN III) and midbrain. A single large pupil can be seen in diabetic patients from infarction of CN III.

REFERENCES

1. Wright BL, Lai JT, Sinclair AJ. Cerebrospinal fluid and lumbar puncture: a practical review. *J Neurol*. 2012;259:1530–1545.
2. Straus SE, Thorpe KE, Holroyd-Leduc J. How do I perform a lumbar puncture and analyze the results to diagnose bacterial meningitis? *JAMA*. 2006;296:2012–2022.
3. National Institute of Neurologic Disorders and Stroke, National Institutes of Health. Spinal cord injury: hope through research. Updated February 8, 2017. Available at <https://www.ninds.nih.gov/Disorders/Patient-Caregiver-Education/Hope-Through-Research/Spinal-Cord-Injury-Hope-Through-Research>. Accessed July 3, 2018.

4. Chad DA, Stone JH, Gupta R. Case 14–2011: A woman with asymmetric sensory loss and paresthesias. *N Engl J Med*. 2011;364:1856–1865.
5. Dyck PJ, Herrmann DN, Staff NP, et al. Assessing decreased sensation and increased sensory phenomena in diabetic polyneuropathies. *Diabetes*. 2013;62:3677–3686.
6. Kanji JN, Anglin RE, Hunt DL, et al. Does this patient with diabetes have large-fiber peripheral neuropathy? *JAMA*. 2010;303:1526–1532.
7. Lipton RB, Bigal ME, Diamond M, et al. Migraine prevalence, disease burden, and the need for preventative therapy. *Neurology*. 2007;68:343–349.
8. Hazard E, Munakata J, Bigal ME, et al. The burden of migraine in the United States: current and emerging perspectives on disease management and economic analysis. *Value Health*. 2009;12(1):55–64.
9. Hale N, Paauw DS. Diagnosis and treatment of headache in the ambulatory care setting: a review of classic presentations and new considerations in diagnosis and management. *Med Clin North Am*. 2014;98:505–527.
10. Lipton RB, Bigal ME, Steiner TJ, et al. Classification of primary headaches. *Neurology*. 2004;63:427–435.
11. Headache Classification Committee of the International Headache Society (IHS) The International Classification of Headache Disorders, 3rd edition. *Cephalalgia*. 2018;38(1):1–211.
12. Hainer B, Matheson E. Approach to acute headache in adults. *Am Fam Physician*. 2013;87:682–687.
13. D’Souza S. Aneurysmal subarachnoid hemorrhage. *J Neurosurg Anesthesiol*. 2015;27:222–240.
14. Mortimer AM, Bradley MD, Stoodley NG, et al. Thunderclap headache: diagnostic considerations and neuroimaging features. *Clin Radiol*. 2013;68:e101–e113.
15. Dill E. Thunderclap headache. *Curr Neurol Neurosci Rep*. 2014;14:437.
16. Bhimraj A. Acute community-acquired bacterial meningitis in adults: an evidence-based review. *Cleve Clin J Med*. 2012;79:393–400.
17. Brouwer MC, Tunkel AR, van de Beek D. Epidemiology, diagnosis, and antimicrobial treatment of acute bacterial meningitis. *Clin Microbiol Rev*. 2010;23:467–492.
18. Logan SA, MacMahon E. Viral meningitis. *BMJ*. 2008;336(7634):36–40.
19. Omuro A, DeAngelis LM. Glioblastoma and other malignant gliomas: a clinical review. *JAMA*. 2013;310:1842–1850.
20. Brouwer MC, Tunkel AR, McKhann GM, et al. Brain abscess. *N Engl J Med*. 2014;371:447–456.
21. Bushnell C, McCullough L. Stroke prevention in women: synopsis of the 2014 American Heart Association/American Stroke Association guideline. *Ann Intern Med*. 2012;160:853–857.
22. Sacco S, Ornello R, Ripa P, et al. Migraine and hemorrhagic stroke: a meta-analysis. *Stroke*. 2012;44:3032–3038.
23. Sacco S, Ricci S, Degan D, et al. Migraine in women: the role of hormones and their impact on vascular diseases. *J Headache Pain*. 2012;13:177–189.
24. MacGregor EA. Migraine. *Ann Intern Med*. 2017;166(7):ITC49–ITC64.
25. Detsky ME, McDonald DR, Baerlocher MO, et al. Does this patient with headache have a migraine or need neuroimaging? *JAMA*. 2006;296:1274–1283.

26. Schwedt TJ, Matharu MS, Dodick DW. Thunderclap headache. *Lancet Neurol.* 2006;5:621–631.
27. Sun-Edelstein C, Bigal ME, Rapoport AM. Chronic migraine and medication overuse headache: clarifying the current International Headache Society classification criteria. *Cephalalgia.* 2009;29:445–452.
28. Fumal A, Schoenen J. Tension-type headache: current research and clinical management. *Lancet Neurol.* 2008;7:70–83.
29. Olesen J, Steiner T, Bousser MG, et al. Proposals for new standardized general diagnostic criteria for the secondary headaches. *Cephalalgia.* 2009;29:1331–1336.
30. De Luca GC, Bartleson JD. When and how to investigate the patient with headache. *Semin Neurol.* 2010;30:131–144.
31. World Health Organization. Implementation guide for the medical eligibility criteria and selected practice recommendations for contraceptive use guidelines. Geneva: World Health Organization; 2018. Available at <http://apps.who.int/iris/bitstream/handle/10665/272758/9789241513579-eng.pdf?ua=1>. Accessed July 3, 2018.
32. Spector JT, Kahn SR, Jones MR, et al. Migraine headache and ischemic stroke risk: an updated meta-analysis. *Am J Med.* 2010;123:612–624.
33. Harris M, Kaneshiro B. An evidence-based approach to hormonal contraception and headaches. *Contraception.* 2009;80:417–421.
34. Kurth T, Slomke MA, Kase CS, et al. Migraine, headache, and the risk of stroke in women: a prospective study. *Neurology.* 2005;64:1020–1026.
35. Dodick DW. Clinical practice. Chronic daily headache. *N Engl J Med.* 2006;354:158–165.
36. Gardner K. Genetics of migraine: an update. *Headache.* 2006;46:S19–S24.
37. Wipperman J. Dizziness and vertigo. *Prim Care.* 2014;41:115–131.
38. Siket MS, Edlow JA. Transient ischemic attack: reviewing the evolution of the definition, diagnosis, risk stratification, and management for the emergency physician. *Emerg Med Clin North Am.* 2012;30:745–770.
39. Cucchiara B, Kasner SE. In the clinic. Transient ischemic attack. *Ann Intern Med.* 2011;154:ITC11–15.
40. Karras C, Aitchison R, Aitchison P, et al. Adult stroke summary. *Dis Mon.* 2013;59:210–216.
41. Nouh A, Remke J, Ruland S. Ischemic posterior circulation stroke: a review of anatomy, clinical presentations, diagnosis, and current management. *Front Neurol.* 2014;5:30.
42. Ishiyama G, Ishiyama A. Vertebrobasilar infarcts and ischemia. *Otolaryngol Clin North Am.* 2011;44:415–435.
43. Runchey S, McGee S. Does this patient have a hemorrhagic stroke? Clinical findings distinguishing hemorrhagic stroke from ischemic stroke. *JAMA.* 2010;303:2280–2286.
44. Yuki N, Hartung H-P. Guillain-Barré Syndrome. *N Engl J Med.* 2012;366:2294–2304.
45. Baggi F, Andreetta F, Maggi L, et al. Complete stable remission and autoantibody specificity in myasthenia gravis. *Neurology.* 2013;80:188–195.
46. Spillane J, Higham E, Kullmann DM. Myasthenia gravis. *BMJ.* 2012;345:e8497.
47. Yoo M, Sharma N, Pasnoor M, et al. Painful diabetic peripheral neuropathy: presentations, mechanisms, and exercise therapy. *J Diabetes Metab.* 2013;Suppl 10:005.

48. Gilron I, Baron R, Jensen T. Neuropathic pain: principles of diagnosis and treatment. *Mayo Clin Proc.* 2015;90:532–545.
49. Benditt DG, Adkisson WO. Approach to the patient with syncope: venues, presentations, diagnoses. *Cardiol Clin.* 2013;31:9–25.
50. Low PA, Tomalia VA. Orthostatic hypotension: mechanisms, causes, management. *J Clin Neurol.* 2015;11:220–226.
51. Berg AT, Berkovic SF, Brodie MJ, et al; Commission on Classification and Terminology of the International League Against Epilepsy. A proposed diagnostic scheme for people with epileptic seizures and with epilepsy: report of the ILAE Task Force on Classification and Terminology, 2005–2009. *Epilepsia.* 2010;51:676–685. Available at <http://onlinelibrary.wiley.com/doi/10.1111/j.1528-1167.2010.02522.x/full>. Accessed July 3, 2018.
52. French JA, Pedley TA. Clinical practice. Initial management of epilepsy. *New Engl J Med.* 2008;359:166–176.
53. American College of Physicians. Epilepsy syndromes and their diagnosis. In: *Neurology, Medical Knowledge Self-Assessment Program (MKSAP) 15*. Philadelphia, PA: American College of Physicians; 2006:74.
54. Elias WJ, Shah BB. Tremor. *JAMA.* 2014;311:948–954.
55. Benito-Leon J. Essential tremor: a neurodegenerative disease? *Tremor Other Hyperkinet Mov (NY).* 2014;4:252.
56. Connolly BS, Lang AE. Pharmacological treatment of Parkinson disease, a review. *JAMA.* 2014;311:1670–1683.
57. Jankovic J. Parkinson's disease: clinical features and diagnosis. *J Neurol Neurosurg Psychiatry.* 2008;79:368–376.
58. Wijemanne S, Jankovic J. Restless legs syndrome: clinical presentation diagnosis and treatment. *Sleep Med.* 2015;16:678–690.
59. Silber MH, Becker PM, Earley C, et al. Willis-Ekbom Disease Foundation revised consensus statement on the management of restless legs syndrome. *Mayo Clin Proc.* 2013;88:977–986.
60. American Academy of Neurology. Neurology clerkship core curriculum guidelines. See also Appendix 2: Guidelines for a Screening Neurologic Examination. Available at <https://www.aan.com/siteassets/home-page/tools-and-resources/academic-neurologist-researchers/clerkship-and-course-director-resources/neurology-clerkship-core-curriculum-guidelines.new.pdf>. Accessed July 4, 2018.
61. McGee S. Ch 56, Visual field testing. In: *Evidence-Based Physical Diagnosis*. 3rd ed. Philadelphia, PA: Saunders; 2012:513–520.
62. McGee S. Ch 20, The pupils. In: *Evidence-Based Physical Diagnosis*. 3rd ed. Philadelphia, PA: Saunders; 2012:176–178.
63. McGee S. Ch 57, Nerves of the eye muscles. In: *Evidence-Based Physical Diagnosis*. 3rd ed. Philadelphia, PA: Saunders; 2012:521–531.
64. Zandian A, Osiro S, Hudson R, et al. The neurologist's dilemma: a comprehensive clinical review of Bell's palsy, with emphasis on current management trends. *Med Sci Monit.* 2014;20:83–90.
65. McGee S. Ch 22, Hearing. In: *Evidence-Based Physical Diagnosis*. 3rd ed. Philadelphia, PA: Elsevier Saunders; 2012:190.

66. Darcy P, Moughty AM. Images in clinical medicine. Pronator drift. *N Engl J Med*. 2013;369:e20.
67. Daum C, Aybek S. Validity of the “drift without pronation” sign in conversion disorder. *BMC Neurol*. 2013;13:31.
68. Stone J, Carson A, Duncan R, et al. Which neurological diseases are most likely to be associated with “symptoms unexplained by organic disease.” *J Neurol*. 2012;259:33–38.
69. Stone J, Carson A, Sharpe M. Functional symptoms and signs in neurology: assessment and diagnosis. *J Neurol Neurosurg Psychiatry*. 2005;76(Suppl 1):i2–i12.
70. Stabler SP. Clinical practice. Vitamin B12 deficiency. *N Engl J Med*. 2013;368:149–160.
71. Kirshblum SC, Burns SP, Biering-Sorensen F, et al. International Standards for Neurological Classification of Spinal Cord Injury (Revised 2011). *J Spinal Cord Med*. 2011;34:535–546.
72. Hallett M. NINDS myotatic reflex scale. *Neurology*. 1993;43:2723.
73. Isaza Jaramillo SP, Uribe Uribe CS, García Jimenez FA, et al. Accuracy of the Babinski sign in the identification of pyramidal tract dysfunction. *J Neurol Sci*. 2014;343:66–68.
74. Forgie SE. The history and current relevance of the eponymous signs of meningitis. *Pediatr Infect Dis J*. 2016;35(7):749–751.
75. McGee S. Ch 24, Meninges. In: *Evidence-Based Physical Diagnosis*. 3rd ed. Philadelphia, PA: Elsevier Saunders; 2012:210–214.
76. Thomas KE, Hasbun R, Jekel J, et al. The diagnostic accuracy of Kernig’s sign, Brudzinski’s sign, and nuchal rigidity in adults with suspected meningitis. *Clin Infect Dis*. 2002;35:46–52.
77. Ward MA, Greenwood TM, Kumar DR, et al. Josef Brudzinski and Vladimir Mikhailovich Kernig: signs for diagnosing meningitis. *Clin Med Res*. 2010;8:13–17.
78. Geiseler PJ, Nelson KE. Bacterial meningitis without clinical signs of meningeal irritation. *South Med J*. 1982;75:448–450.
79. Puxty JA, Fox RA, Horan MA. The frequency of physical signs usually attributed to meningeal irritation in elderly patients. *J Am Geriatr Soc*. 1983;31:590–592.
80. Afhami S, Dehghan Manshadi SA, Reza Hosseini O. Jolt accentuation of headache: can this maneuver rule out acute meningitis? *BMC Research Notes*. 2017;10:540.
81. McGee S. Ch 62, Disorders of nerve roots, plexuses. In: *Evidence-Based Physical Diagnosis*. 3rd ed. Philadelphia, PA: Elsevier Saunders; 2012:607–609.
82. Mendizabal M, Silva MO. Asterixis. *N Engl J Med*. 2010;363:e14.
83. Edlow JA, Rabinstein A, Traub SJ, et al. Diagnosis of reversible causes of coma. *Lancet*. 2014;384(9959):2064–2076.
84. Moore SA, Wijdicks EF. The acutely comatose patient: clinical approach and diagnosis. *Semin Neurol*. 2013;33:110–120.
85. Wijdicks EF. *The Comatose Patient*. 2nd ed. New York: Oxford University Press; 2014.
86. Henry TR, Ezzeddine MA. Approach to the patient with transient alteration of consciousness. *Neurol Clin Pract*. 2012;2:179–186.
87. Pope JV, Edlow JA. Avoiding misdiagnosis in patients with neurological emergencies. *Emerg Med Int*. 2012;2012:949275.

88. Brown EN, Lydic R, Schiff ND. General anesthesia, sleep, and coma. *N Engl J Med*. 2010;363:2638–2650.
89. Teasdale G, Jennett B. Assessment of coma and impaired consciousness. A practical scale. *Lancet*. 1974;304(7872):81–84.
90. Sandroni C, Geocadin RG. Neurological prognostication after cardiac arrest. *Curr Opin Crit Care*. 2015;21:209–214.
91. Sandroni C, Cariou A, Cavallaro F, et al. Prognostication in comatose survivors of cardiac arrest: an advisory statement from the European Resuscitation Council and the European Society of Intensive Care Medicine. *Resuscitation*. 2014;85:1779–1789.
92. Centers for Disease Control and Prevention. Stroke. 2018. Available at <https://www.cdc.gov/stroke/index.htm>. Accessed July 4, 2018.
93. Powers WJ, Rabinstein AA, Ackerson T, et al. 2018 Guidelines for the early management of patients with acute ischemic stroke: a guideline for healthcare professionals from the American heart association/American stroke association. *Stroke*. 2018;49:e46–e110.
94. American Heart Association/American Stroke Association. Stroke warning signs. Available at https://www.strokeassociation.org/STROKEORG/WarningSigns/Stroke-Warning-Signs-and-Symptoms_UCM_308528_SubHomePage.jsp. Accessed July 4, 2018.
95. Meschia JF, Bushnell C, Boden-Albala B, et al. Guidelines for the primary prevention of stroke: a statement for healthcare professionals from the American Heart Association/American Stroke Association. *Stroke*. 2014;45:3754–3832.
96. Jonas DE, Feltner C, Amick HR, et al. Screening for asymptomatic carotid artery stenosis: a systematic review and meta-analysis for the U.S. Preventive Services Task Force. *Ann Intern Med*. 2014;161:336–346.
97. LeFevre ML; U.S. Preventive Services Task Force. Screening for asymptomatic carotid artery stenosis: U.S. Preventive Services Task Force recommendation statement. *Ann Intern Med*. 2014;161:356–362.
98. Pop-Busui R, Boulton AJ, Feldman EL, et al. Diabetic neuropathy: a position statement by the American Diabetes Association. *Diabetes Care*. 2017;40:136–154.
99. American Diabetes Association. Standards of Medical Care in Diabetes—2016. *Diabetes Care*. 2016;39(Supplement 1):S1–S112.
100. Kernan WN, Ovbiagele B, Black HR, et al. Guidelines for the prevention of stroke in patients with stroke and transient ischemic attack: a guideline for healthcare professionals from the American Heart Association/American Stroke Association. *Stroke*. 2014;45:2160–2236.

UNIT 3

Special Populations

CHAPTER 25

Children: Infancy through Adolescence

Peter G. Szilagyi, MD, MPH

The Bates' suite offers these additional resources to enhance learning and facilitate understanding of this chapter:

- *Bates' Pocket Guide to Physical Examination and History Taking*, 9th edition
- *Bates' Visual Guide to Physical Examination* (Vol. 2: Head-to-Toe Assessment: Infant; Vol. 3: Head-to-Toe Assessment: Child)
- thePoint online resources, for students and instructors:
<http://thepoint.lww.com>

Chapter Content Guide

- General Principles of Child Development
- Surveillance of Development
- Key Components of Health Promotion
 - Sections
 - Newborns and Infants
 - Preschool and School-Aged Children
 - Adolescents

Section Organization:

- Health History: General Approach
- Surveillance of Development
 - Physical Development
 - Cognitive and Language Development
 - Social and Emotional Development

- Physical Examination: General Approach
- Techniques of Examination
- Recording Your Findings
- Health Promotion and Counseling: Evidence and Recommendations

This chapter highlights clinical assessments for each pediatric age group: newborns or neonates (0–30 days of age), infants (1 month–1 year), preschool children (1–5 years), school-aged children (6–11 years), and adolescents (12–18 years), as shown in Figures 25-1 to 25-3. It begins with general principles of development and key components of health promotion. Each age group is then covered in separate sections, with relevant discussions of history taking, development surveillance, techniques of examination, and health promotion and counseling.



FIGURE 25-1. Infants have surprising abilities.

Inexperienced examiners are often intimidated when approaching a tiny baby or an upset child, especially under the watchful eyes of anxious parents. When examining infants and children, the sequence should vary according to the child's age and comfort level. *Perform less invasive maneuvers early and potentially distressing maneuvers near the end of the examination.* For example, auscultate the heart and lungs early and examine the ears and mouth and palpate the abdomen near the end. *If the child reports pain in one area,*

examine that area last. Although it is initially challenging, you will come to enjoy almost all pediatric encounters.



FIGURE 25-2. A drive for independence appears in school-aged children.

GENERAL PRINCIPLES OF CHILD DEVELOPMENT

Childhood is a period of remarkable physical, cognitive, and social growth—by far the greatest in a person's lifetime. Within a few short years, children's weight increases 20-fold, they acquire sophisticated language and reasoning, develop complex social interactions, and progress toward mature adults (Fig. 25-4 and Box 25-1). Understanding the normal physical, cognitive, and social development of children facilitates effective interviews and physical examinations and is the basis for distinguishing normal from abnormal findings.¹⁻³



FIGURE 25-3. Social interactions become important in adolescence.

Box 25-1. Four Principles of Child Development

1. Child development proceeds along a predictable pathway.
2. The range of normal development is wide.
3. mVarious physical, social, and environmental factors, as well as diseases, can affect child development and health.
4. The child's developmental level affects how you conduct the history and physical examination.



FIGURE 25-4. Parents can enhance the development of their children through play.
(Used with permission from Shutterstock. By Marcos Mesa Sam Wordley.)

- Principle #1: *Child development proceeds along a predictable pathway* governed by the maturing brain. You can measure age-specific milestones and use them to characterize development as normal or abnormal (i.e., typical or atypical). Because your health care visit and physical

examination take place at one point in time, you need to determine where the child fits along a developmental trajectory. Milestones are achieved in a predictable order. *Loss of milestones is always concerning.*

- Principle #2: *The range of normal (typical) development is wide.* Children mature at different rates. Each child's physical, cognitive, and social development should fall within a broad developmental range.
- Principle #3: *Various physical, social, and environmental factors, as well as diseases, can affect child development and health.* For example, chronic illnesses, child abuse, and adverse childhood experiences (ACEs) can all cause detectable physical abnormalities or alter the rate and course of development. Additionally, *children with physical or cognitive disabilities may not follow the expected age-specific developmental trajectory (Fig. 25-5).*
- Principle #4: *The child's developmental level affects how you conduct the clinical history and physical examination.* For example, interviewing a 5-year-old is fundamentally different than interviewing an adolescent. Both the order and style differ from the adult examination. Before performing a history and physical examination, attempt to ascertain the child's approximate developmental level and adapt your evaluation to that level. An understanding of typical child development helps you achieve these tasks.⁴



FIGURE 25-5. Child development is affected by many factors including genetics (this child has Down syndrome).

SURVEILLANCE OF DEVELOPMENT

A child's development proceeds along a predictable pathway. They progress through milestones in an orderly fashion, attaining these functions in a clear and sequential process. Developmental assessment is the process of mapping the status of a child compared with other children of similar age. Information about the child's development and behavior are gathered from multiple sources which can involve direct observation of the child's behavior as well as expressed concerns from parents and others.⁵⁻⁷

In general, pediatric clinicians assess five critical domains of development: *physical* including *gross* and *fine motor skills*, *cognitive* (or *problem-solving*), *language* (communication), and *social-emotional domains*.

Physical Development

Physical development encompasses both *gross* and *fine motor* abilities. Examples of gross motor skills include walking, sitting, or transferring from one position to another. Manipulation of objects with the hands in order to eat, draw, or play are examples of fine motor skills.^{8,9} Milestones in these two developmental domains are what most parents and caregivers are most familiar with. Any delay in achieving a physical development milestone often prompts visits to clinicians due to parental concern.

Cognitive Development

Cognitive development is a measure of the child's ability to problem solve through intuition, perception, and verbal and nonverbal reasoning.⁷ It also involves the child's ability to retain information and then to apply it when appropriate.^{8,9}

Language Development

Language development consists of the ability of a child to articulate, receive, and express information. It also involves nonverbal modes of communication such as waving and head nodding. A child develops these skills through their ability to put words together to express a thought which can also be influenced by their interaction with their environment.^{8,9}

Social and Emotional Development

Social and emotional development encompasses the child's ability to form and maintain relationships. It also measures their responsiveness to the presence of others. It involves the formation of self-help skills in various activities of daily living, such as feeding, dressing, and toileting.^{8,9}

The American Academy of Pediatrics (AAP) recommends the use of standardized screening instruments to assess these developmental domains.¹⁰ These screening instruments should be used as adjuncts to a comprehensive developmental examination and are practical to use in clinical settings with reasonable sensitivity and specificity for identifying developmental delays. Several developmental screening instruments have been tested widely and

validated in many nations and include the Ages and Stages Questionnaire (ASQ),¹¹ the Early Language Milestone Scale (ELM Scale-2),^{12,13} the Modified Checklist for Autism in Toddlers (MCHAT),¹³ the Parents' Evaluation of Developmental Status (PEDS),¹⁴ and the Survey of Well-Being of Young Children (SWYC).¹⁵

Pediatric clinicians should use these standardized instruments periodically during preventive health visits because they perform better than a clinician's physical examination in identifying developmental delays, which can often be subtle and challenging to determine because of the wide spectrum of normal development in children. Suspected delays warrant further examination.

If a cooperative child fails items on a standardized screening instrument, developmental delay is possible, necessitating more precise testing and evaluation.

Developmental Quotient

A normative measure of development is the developmental quotient:¹⁶

$$\text{Development quotient} = \frac{\text{Development age}}{\text{Chronologic age}} \times 100$$

Developmental Quotients:

- >85 = Normal
- 70–85 = Possibly delayed; follow-up needed
- <70 = Delayed

Assess the development of an infant or child using standard scales for each type of development. Assign to each child a gross motor developmental quotient, a fine motor developmental quotient, a cognitive developmental quotient, and so forth. Importantly, these estimates are never a perfect assessment of a child's development or potential because both can change over time (see [Box 25-2](#) for an example of its application).¹⁷

Box 25-2. Case Examples of Gross and Fine Motor Developmental Quotients

Gross Motor Development

A 12-month-old child who is just pulling to stand (gross motor developmental age of 9 months), cruising (10 months), and walking when both hands are held (10 months) has a gross motor developmental age of 10 months. This child's gross motor developmental quotient is:

$$\left(\frac{10}{12} \times 100\right) = 83$$

This child is in the gray zone, is likely to do well without intervention, but requires close follow-up.

Fine Motor Development

A 12-month-old child can transfer objects from hand to hand (a fine motor developmental age of 6 months), rake objects into his palm (7 months), and pull things (7 months). He cannot hold blocks in each hand and does not have thumb and finger grasp (8–9 months). He has normal primitive reflexes (most absent), increased tone, scissoring of legs when held, spasticity, and delays on the gross motor part of a standardized developmental screening instrument. This child's fine motor developmental quotient is:

$$\left(\frac{7}{12} \times 100\right) = 58$$

This child is delayed in fine motor development and has signs of *cerebral palsy*.



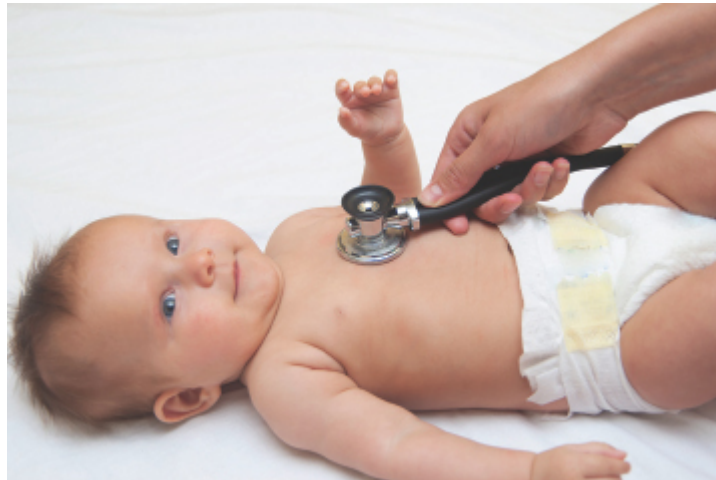

FIGURE 25-6. Clinician examining an infant. (Used with permission from Shutterstock. By Olha Birieva.)



FIGURE 25-7. Clinician with a 3-year-old child. (Used with permission from Shutterstock. By didesign021.)

KEY COMPONENTS OF HEALTH PROMOTION

Benjamin Franklin noted that “*an ounce of prevention is worth a pound of cure.*” This adage is particularly true for children and adolescents because prevention and health promotion at a young age can result in improved health outcomes for decades (Figs. 25-6 to 25-8). Pediatric clinicians dedicate substantial time to health supervision visits and health promotion activities.



FIGURE 25-8. Clinician with an adolescent. (Used with permission from Shutterstock. By Alexander Rath.)

Several national and international organizations have developed guidelines for health promotion in children.^{18–20} Current concepts of health promotion include the detection and prevention of disease as well as active promotion of the well-being of children and their families spanning physical, cognitive, emotional, and social health.

Every interaction with a child and family is an opportunity for health promotion. From the interview to the physical examination, think of your interactions as an opportunity for two important tasks: the detection of clinical problems and the promotion of health. Capitalize on the examination to offer age-appropriate guidance about the child's development. Provide suggestions about reading, conversing, playing music, and optimizing opportunities for gross and fine motor development. Advise parents about upcoming developmental stages and strategies to encourage their child's development. Parents are the major agents of health promotion for children and your advice is implemented through them.

The AAP publishes guidelines for *health supervision visits* and the key age-appropriate components of these visits (see www.healthychildren.org). Remember that children and adolescents who have a chronic illness or high-risk family or environmental circumstances will probably require more frequent visits and more intensive health promotion. Key health promotion issues and strategies, tailored for specific age groups, are found throughout this chapter.

Integrate explanations of your physical findings with health promotion. Provide advice about expected maturational changes or how health behaviors can affect physical findings (e.g., exercise may reduce blood pressure and prevent obesity). Be sure to demonstrate the relationship between healthy lifestyles and physical health. For example, give parents a copy of their child's body mass index (BMI) result along with advice for healthy eating and exercise.

Childhood immunizations are a mainstay for health promotion and have been heralded as the most significant clinical achievement in public health worldwide. The childhood immunization schedule is updated yearly. Updates are published widely and disseminated on websites of the Centers for Disease Control and Prevention (CDC) (see www.cdc.gov) and the AAP.^{21,22}

Age-specific screening procedures are performed at specific ages. These include: newborn genetic and metabolic screening, newborn screening for hearing and critical congenital heart disease (oximetry), and (if appropriate) newborn screening for bilirubin, growth parameters and developmental screening and behavioral/mental health screening at all ages, blood pressure screening after age 3 years, BMI screening after age 2 years, and vision and hearing screening at key ages. In addition, health experts now recommend screening for poverty and social risk factors on a regular basis because these social determinants greatly affect a child's health. Increasingly, standardized screening instruments are being used to assist clinicians in identifying abnormalities and risks. In addition, screening procedures recommended for all children at certain ages or for specific high-risk patients (depending on the test) include tests for lead poisoning, anemia, tuberculosis exposure, dyslipidemia, and sexually transmitted infections. There is variation worldwide in recommendations for screening tests; the AAP recommendations are provided at https://www.aap.org/en-us/Documents/periodicity_schedule.pdf.

Anticipatory guidance is a major component of the pediatric visit.¹⁹ Key areas cover a broad range of topics, from clinical to developmental, social, and emotional health (Box 25-3).

Box 25-3. Key Components of Pediatric Health Promotion

1. Age-appropriate developmental achievement of the child
 - Physical (maturation, growth, puberty)
 - Motor (gross and fine motor skills)
 - Cognitive (developmental milestones, language, school performance)
 - Emotional (self-regulation, mood, self-efficacy, self-esteem, independence)
 - Social (social competence, self-responsibility, integration with family and community, peer interactions)
2. Health supervision visits
 - Periodic assessment of physical, developmental, socio-emotional, and oral health
 - More frequent visits for children with special health care needs
3. Integration of physical examination findings with health promotion
4. Immunizations
5. Screening procedures
6. Oral health
7. Anticipatory guidance^{19,21}
 - Healthy habits
 - Nutrition and healthy eating

- Safety and prevention of injury
- Physical activity
- Sexual development and sexuality
- Self-responsibility, efficacy, and healthy self-esteem
- Family relationships (interactions, strengths, supports)
- Positive parenting strategies
- Reading aloud with the child
- Emotional and mental health
- Oral health
- Recognition of illness
- Sleep
- Screen time
- Prevention of risky behaviors
- School and vocation
- Peer relationships
- Community interactions

8. Partnership among health care provider, child/adolescent, and family

NEWBORNS AND INFANTS

The first year of life, or infancy, is divided into the neonatal period (the first 28 days) and the post neonatal period (29 days to 1 year).

HEALTH HISTORY: GENERAL APPROACH

The newborn visit, which is generally performed within the first 12 to 24 hours after delivery, is a critical opportunity for the health care provider to engage with the family, learn about the newborn's family and environment, understand key aspects of the pregnancy, bond with the family, and observe the family's interactions with the newborn. It is also a time to demonstrate the newborns' abilities, and to role-model interactions with the newborn. Remember that although parents will be elated with the birth of their newborn, they will also be exhausted, anxious about whether their baby is healthy, and filled with questions about the care and nurturing of their newborn. It is vital to address any concerns of parents and to empathize with their natural anxieties and questions.

The initial visit can be challenging because there is a lot to learn about the newborn and parents. Experienced clinicians learn to combine history-taking

with anticipatory guidance, so that the history feels like a conversation with new parents. An empathetic, calm, and helpful clinician can be a source of incredible guidance and comfort to parents and serves to create an important bond between parents and clinicians. Important parts of the health history are shown in [Box 25-4](#).

Box 25-4. Key Components of the Health History for the Newborn Visit ¹⁸

Questions and concerns by parents

- Questions about the newborn, home, prenatal course or delivery
- Concerns about newborn's physical features
- Concerns and questions about newborn care

Prenatal history, labor, and delivery

- Pregnancy history, complications, prenatal diagnoses
- Maternal and paternal physical and mental health
- Maternal use of tobacco, alcohol, drugs
- Labor and delivery experience or complications
- Prior pregnancies and siblings

Neonatal course prior to the visit

- Health and well-being of mother, other family members
- Plans for breastfeeding or bottle feeding (or both)

Neonatal history

- How it is going overall, specific issues of concern
- Cultural beliefs

Family history

- Comprehensive history if time permits

Social history

- Social determinants (living situation, concerns about food, housing, utilities, parental relationship, adults caring for the newborn, family support, family violence, concerns about finances)
- Alcohol, tobacco, drug use (even if not during pregnancy)
- Any social concerns by parents
- Siblings, other family members, babysitter

Parents' observation of their newborn's behavior and activity

- What the newborn has been able to do so far
- Level of activity, attachment

Feeding and nutrition

- Type of feeding, how feeding is going
- Details of feeding (breast or bottle)

Sleeping, stooling, urination

- Frequency and color of stools and urine

- Sleeping duration, falling asleep

Safety

- Car safety seats
- Safe sleep

Anticipatory guidance about newborn care

- Illness prevention
- Dressing, protection against heat, pets, safe home environment
- Care of newborn's body (umbilicus, penis including circumcision decision, etc.)
- Upcoming visits, when to call for advice

Source: Adapted from Bright Futures.

SURVEILLANCE OF DEVELOPMENT

Physical Development

Newborns have surprising abilities, such as fixing upon and following human faces. Neurologic development progresses centrally to peripherally. Thus, newborns learn head control before trunk control and use of arms and legs before use of hands and fingers (Fig. 25-9).

Physical growth during infancy is faster than at any other age (Box 25-5).²³ By 1 year, the infant's birth weight should have tripled and height increased by 50% from weight and height at birth.



FIGURE 25-9. Sitting up is a developmental milestone among infants.

Box 25-5. Developmental Milestones: Birth to 12 Months

Age	Gross Motor	Fine Motor	Language	Social-Emotional
1 month	Lifts chin up in prone position Turns head up when prone	Hands fisted	Makes throaty noises Startles to sound	Discriminates parents' voice Follows face
4 months	Sits with support No head lag Rolls from front to back	Hands predominantly open Reaches for objects	Laughs out loud Stops crying to soothing voice	Social smile
6–7 months	Sits propped on hands Lateral protection Bounces when held	Transfers objects from hand to hand Reaches out with one hand Feeds self cracker	Babbles, consonant sounds Understands “no”	Enjoys reflection in mirror Looks from object to parent and back when wanting help
9 months	Pulls to stand Bear walks Begins creeping	Pincer grasp Bangs two cubes together	Says “mama” nonspecifically Imitates sounds Orients to name	Follows a point Enjoys peek a boo Develops stranger anxiety
12 months	Stands independently Starts taking first steps	Scribbles Hold crayon Makes tower with two cubes	Says one word with meaning Points to get objects Follows one-step commands with gestures	Shows objects to parents to share

Sources: Scharf R et al. *Pediatr Rev.* 2016;37(1); Gerber RJ et al. *Pediatr Rev.* 2010;31(7):267–277; Wilks T et al. *Pediatr Rev.* 2010;31(9):364–367; Gerber RJ et al. *Pediatr Rev.* 2011;32(12):533–536.

Activity, exploration, and environmental manipulation contribute to learning. By 3 months, typical infants lift their heads and clasp their hands. By 6 months, they roll over, reach for objects, turn to voices, and possibly sit with support. With increasing peripheral coordination, infants reach for objects, transfer them from hand to hand, crawl, stand by holding on, and play with objects by banging and grabbing. At 1 year, children may be standing and even trying to walk (Fig. 25-10).²⁴



FIGURE 25-10. Children often take their first steps after 1 year.

Cognitive and Language Development

Exploration fosters increased understanding of self and environment. Infants reach for objects and learn cause and effect (e.g., shaking a rattle produces sound), object permanence, and use of toys. By 9 months, they imitate sounds, orient to their own name and they may recognize the examiner as a stranger deserving wary cooperation. Infants seek comfort from parents during examinations. They will actively manipulate reachable objects such as your stethoscope. Language development proceeds from cooing at 2 months, to babbling at 6 months, to saying one to three words by 1 year.²⁵

If infants are not making age-appropriate sounds and language, consider testing for a hearing deficit.

Social and Emotional Development

Understanding of self and family also matures. By a month of age infants can recognize parents' voice and follow a face, and by 4 months they smile back at you. Social tasks include bonding, attachment to caregivers, and trust that caregivers will meet their needs.

Temperaments vary. Some infants are predictable, adaptable, and respond positively to new stimuli; others are less so and respond intensely or negatively. Because environment affects social development, observe the infant's interactions with caregivers. An infant's cognitive and social-emotional development are often assessed together with the comprehensive neurologic examination.

An infant or toddler who has developmental skills that plateau or are out of sequence needs evaluation for an underlying developmental disability such as *autism* or *cerebral palsy*.

PHYSICAL EXAMINATION: GENERAL APPROACH

Newborns

The first pediatric examination is performed immediately after delivery by obstetrical or pediatric clinicians. Examining newborns immediately after birth is important for determining general condition, developmental status, abnormalities in gestational development, and any congenital abnormalities. A comprehensive pediatric examination is generally performed within 24 hours of birth (Fig. 25-11). This examination may reveal diseases of cardiac, respiratory, or neurologic origin. Listen to the anterior thorax with your stethoscope, palpate the abdomen, and inspect the head, face, oral cavity, extremities, genitalia, and perineum.



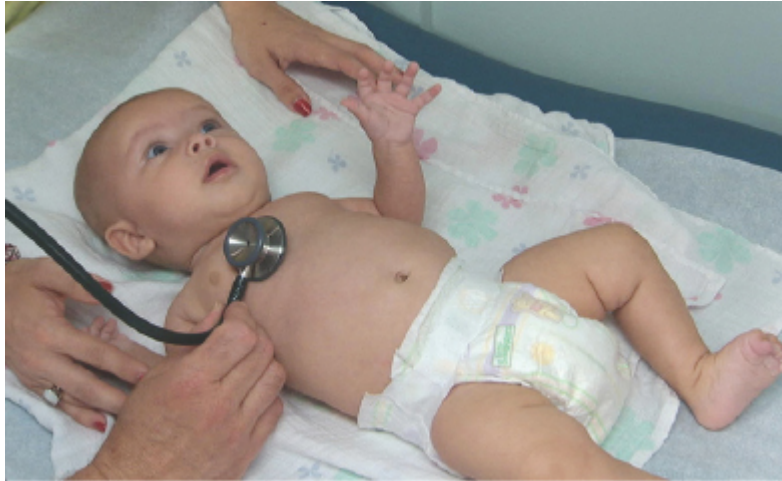

FIGURE 25-11. Physical examination starts soon after birth.

Refer to the section, “Techniques of Examination: Infants,” for a complete physical examination, p. 948.

Subsequent physical examinations of newborns occur at regular intervals or when the infant is ill. **If possible, do the physical examination in front of the parents so that they can interact with you and ask questions (Box 25-6).** This is an excellent opportunity to educate parents about their baby and what their baby can do.

Some abnormalities on physical examination are actually identified by parents who have noted an abnormality in their infant. Therefore, asking parents to point out any concerns or questions may help identify subtle abnormalities. Some examples include birthmarks, skin tags, asymmetries, dimples along the lower spine, or abnormal movements.

Box 25-6. Tips for Examining Newborns

- Examine the newborn in the presence of the parents.
- Swaddle and then undress the newborn as the examination proceeds.
- Dim the lights and rock the newborn to encourage the eyes to open.
- Observe feeding, if possible, particularly breastfeeding.
- Demonstrate calming maneuvers to parents (e.g., swaddling).
- Observe and teach parents about transitions as the newborn arouses.
- A typical sequence for the examination of the newborn:
 - Careful observation before (and during) the examination

- Heart
- Lungs
- Head, neck, and clavicles
- Ears and mouth
- Hips
- Abdomen and genitourinary system
- Lower extremities, upper extremities, back
- Eyes, whenever they are spontaneously open or at end of examination
- Skin, as you go along
- Neurologic system

Studies by Dr. T. Berry Brazelton and others have demonstrated the wide range of abilities in newborns (Box 25-7).²⁶ Parents will be delighted by these abilities. You can demonstrate some of these abilities during your physical examination. For example, you can show how newborns quiet down as you speak softly to them and how they follow you with their eyes if you move your face slowly back and forth while talking to them and smiling.

Asymmetric movements of the arms or legs (if persistent and substantial) may suggest central or peripheral neurologic deficits, birth injury (such as a fractured clavicle or brachial plexus injury), or congenital anomalies.

Parents may have questions about their newborn's physical appearance, so stating normal findings as you go can be reassuring. Observe parents' interacting with their newborn and reinforce positive parenting behaviors. If a mother has concerns about breastfeeding technique, observe how well the newborn latches on and sucks. Breastfeeding is physiologically and psychologically ideal, but many mothers need help and support at first. Be empathetic to the normal stress of breastfeeding. Early detection of difficulties and anticipatory guidance can promote and sustain breastfeeding.

Newborns are most responsive 1 to 2 hours after a feeding, when they are neither too satiated and sleepy nor too hungry. Start with the newborn swaddled and comfortable. Then, for gradual stimulation and arousal, undress the newborn as the examination proceeds. If the newborn becomes agitated, with the parents' permission use a pacifier or a bottle of formula (if not breastfeeding) or allow the baby to suck on your gloved finger. Reswaddle the baby long enough to complete the parts of the examination that require a quiet baby.

Box 25-7. What a Newborn Can Do

Core Elements²⁶

Newborns use all five senses. For example, they will look at human faces and turn to a parent's voice.

Newborns are unique individuals. Marked differences exist in temperaments, personality, behavior, and learning.

Newborns interact dynamically with caregivers—a two-way street!

Examples of Complex Newborn Behavior

Habituation	Ability to selectively and progressively shut out negative stimuli (e.g., a repetitive sound)
Attachment	A reciprocal, dynamic process of interacting and bonding with the caregiver
State regulation	Ability to modulate the level of arousal in response to different degrees of stimulation (e.g., self-consoling)
Perception	Ability to regard faces, turn to voices, quiet in presence of singing, track colorful objects, respond to touch, and recognize familiar scents

Newborns who do not demonstrate these behaviors may have a neurologic condition, drug withdrawal, or a serious illness such as infection.

Infants

Start with the infant sitting or lying in the parent's lap (Fig. 25-12). If the infant is tired, hungry, or ill, ask the parent to hold the baby against the parent's chest. Make sure appropriate toys, a blanket, or other familiar objects are nearby. A hungry infant may need to be fed before you initiate the examination (Box 25-8).



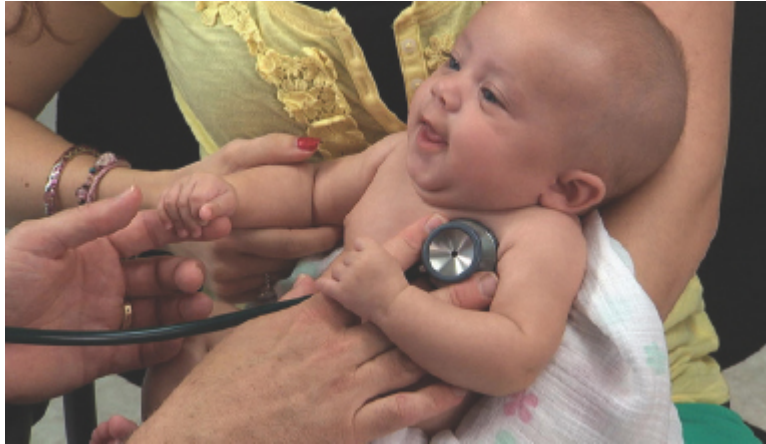

FIGURE 25-12. Start the examination while the child is still on the parent's lap.

Many neurologic conditions can be diagnosed during this general part of the examination. For example, you can detect hypotonia, conditions associated with irritability or signs of cerebral palsy (see neurologic examination below).

Box 25-8. Tips for Examining Infants

- Approach the infant gradually, using a toy or object for distraction.
- Perform as much of the examination as possible with the infant in the parent's lap.
- Speak softly to the infant or mimic the infant's sounds to attract attention.
- If the infant is cranky, make sure he or she is well fed before proceeding.
- Ask a parent about the infant's strengths to elicit useful developmental and parenting information.
- Don't expect to do a head-to-toe examination in a specific order. Work with what the infant gives you and save the mouth and ear examination for last.

Close observation of an awake infant sitting on the parent's lap can reveal potential abnormalities of tone, conditions with abnormal skin color, jaundice or cyanosis, jitteriness, or respiratory problems. Observe parent–infant interactions. Watch the parent's affect when talking about the infant. Note the parent's manner of holding, moving, dressing, and comforting the infant. Assess and comment on positive interactions, such as the obvious pride in the mother's face in [Figure 25-13](#).



FIGURE 25-13. Children can have fun during the developmental examination.

Observation of the infant's communication with the parent can reveal abnormalities such as *developmental delay*, *language delay*, *hearing deficits*, or *inadequate parental attachment*. Likewise, such observations may identify maladaptive nurturing patterns that may stem from *maternal depression* or *inadequate social support*.

Infants do not object to having their clothing removed. To keep yourself and your surroundings dry, it is wise to leave the diaper in place throughout the examination; remove it only to examine the genitals, rectum, and hips.

Use developmentally appropriate methods such as *distraction* and *play* to examine the infant. Because infants pay attention to one thing at a time, it is relatively easy to distract the infant from the examination as it is performed. You can use a moving object, a flashing light, a toy, a game of peek-a-boo (for older infants), tickling, or any sort of noise.

If you cannot distract the infant or engage the awake infant with an object, your face, or a sound, consider a possible *visual* or *hearing deficit*.

TECHNIQUES OF EXAMINATION: INFANTS

Assessment at Birth

Apgar Score.

The Apgar score is an assessment of the newborn immediately after birth.²² Its five components classify the newborn's neurologic recovery from the stress of birth and immediate cardiopulmonary adaptation to extrauterine life. Score each newborn at 1 and 5 minutes after birth (Box 25-9). Scoring is based on a 3-point scale (0, 1, or 2) for each component. Total scores range from 0 to 10. Scoring may continue at 5-minute intervals until the score is >7. If the 5-minute Apgar score is 8 or more, proceed to a more complete examination.²³

Gestational Age and Birth Weight.

Classify newborns according to their gestational age of maturity and birth weight (Box 25-10). These classifications help predict clinical problems and morbidity.²² Some clinical practice guidelines address the potential challenges of infants born before a certain gestational age or below a specific birth weight.

Gestational age is based on specific neuromuscular signs and physical characteristics that change with gestational maturity. The Ballard Scoring System²⁴ estimates gestational age to within 2 weeks, even in extremely premature infants. A complete Ballard Scoring System, with instructions for assessing neuromuscular and physical maturity, is included in Figure 25-14.

Box 25-9. Apgar Scoring System

Clinical Sign	Assigned Score		
	0	1	2
Heart rate	Absent	<100	>100
Respiratory effort	Absent	Slow and irregular	Good; strong
Muscle tone	Flaccid	Some flexion of the arms and legs	Active movement
Reflex irritability ^a	No responses	Grimace	Vigorous cry, sneeze, or cough
Color	Blue, pale	Pink body, blue	Pink all over

extremities			
1-Minute Apgar Score		5-Minute Apgar Score	
8–10	Normal	8–10	Normal
5–7	Some nervous system depression	0–7	High risk for subsequent central nervous system and other organ system dysfunction
0–4	Severe depression, requiring immediate resuscitation		

^aReaction to suction of nares with bulb syringe.

Example of Apgar score calculation for a newborn with hypoxia:

Heart rate = 110 [2]

Respiratory effort = slow, irregular [1]

Muscle tone = some flexion of arms/legs [1]

Reflex irritability = grimace [1]

Color = blue, pale [0]

Apgar score = 5

Box 25-10. Classification by Gestational Age and Birth Weight

Gestational Age Classification	Gestational Age
Preterm	<37 weeks
Late preterm	34–36 weeks
Term	37–41 weeks
Postterm	>42 weeks
Birth Weight Classification	Weight
Extremely low birth weight	<1,000 g
Very low birth weight	<1,500 g
Low birth weight	<2,500 g
Normal birth weight	≥2,500 g

Preterm infants are at risk for both short-term complications (mainly respiratory and cardiovascular) as well as long-term sequelae (e.g., neurodevelopmental).

A useful classification ([Box 25-11](#)) is derived from the gestational age and birth weight on the intrauterine growth curve.

Box 25-11. Newborn Classifications

Category	Abbreviation	Percentile
Small for gestational age	SGA	<10th
Appropriate for gestational age	AGA	10th–90th
Large for gestational age	LGA	>90th

LGA infants may experience difficulties during birth. Infants of mothers with diabetes are often LGA and may have metabolic abnormalities shortly after birth, as well as congenital anomalies.

A common complication among LGA newborns is hypoglycemia, which can result in jitteriness, irritability, cyanosis, or other health issues.

[Figure 25-15](#) displays the intrauterine growth curves for the 10th and 90th percentiles and depicts the categories of maturity for newborns based on gestational age and birth weight.

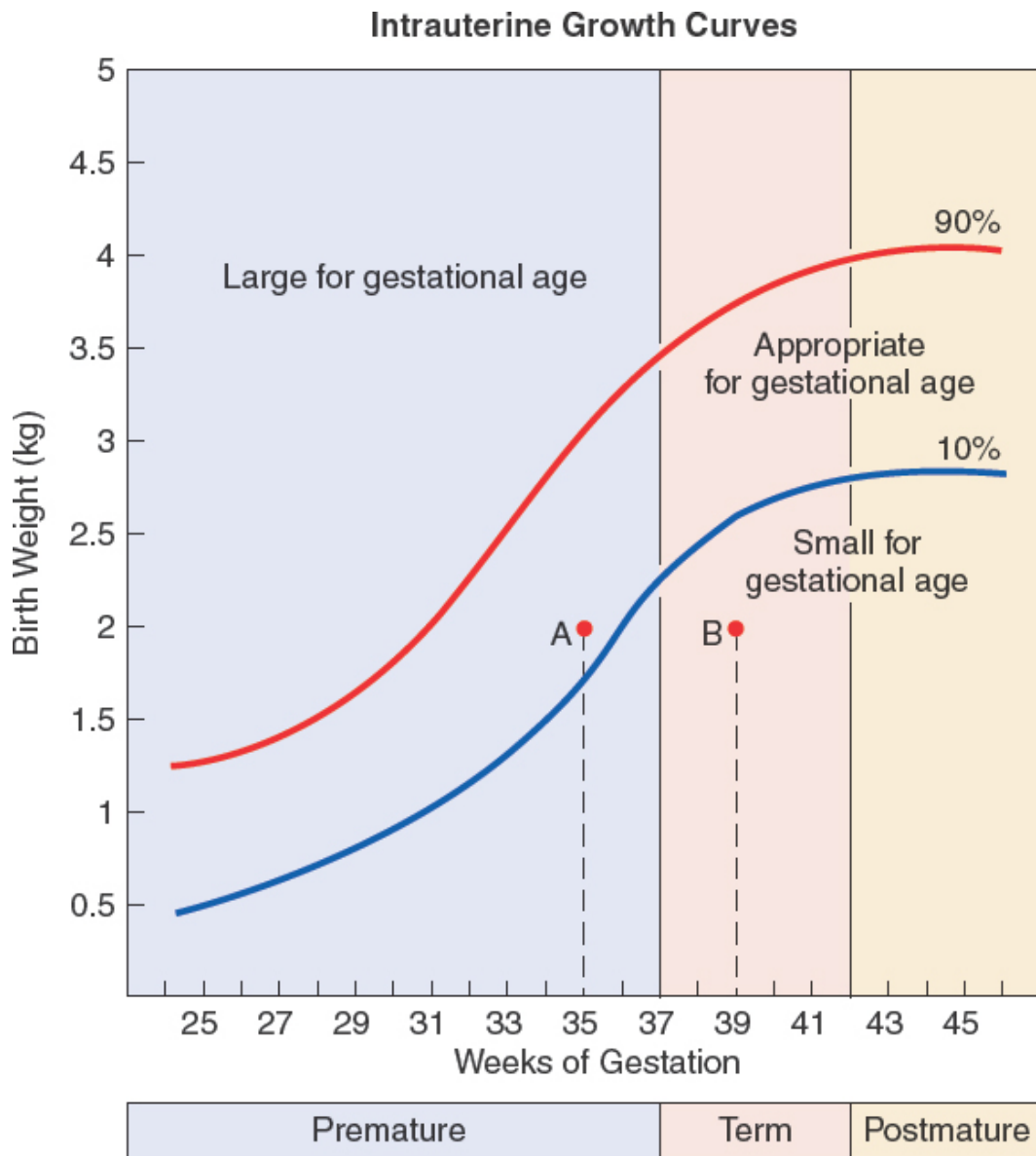

FIGURE 25-15. Level of intrauterine growth based on gestational age and birth weight of liveborn, single, white infants. Point A represents a premature infant; point B indicates an infant of similar birth weight who is mature but SGA. (Adapted from Sweet YA. Classification of the low-birth-weight infant. In: Klaus MH, Fanaroff AA, eds. *Care of the High-Risk Neonate*. 3rd ed. WB Saunders; 1986. Copyright © 1986 Elsevier. With permission.)

While no etiology is noted for many SGA infants, known causes include fetal, placental, and maternal factors. Maternal smoking is associated with SGA newborns. SGA newborns are at risk for hypoglycemia.

The three babies shown in [Figure 25-16](#) were all born at 32 weeks' gestational age and weighed 600 g (SGA), 1,400 g (AGA), and 2,750 g (LGA). Each of these categories has a different mortality rate, highest for preterm SGA and LGA infants, and lowest for term AGA infants.

Preterm infants are more prone to respiratory distress syndrome, apnea, patent ductus arteriosus (PDA) with left-to-right shunt, and infection.



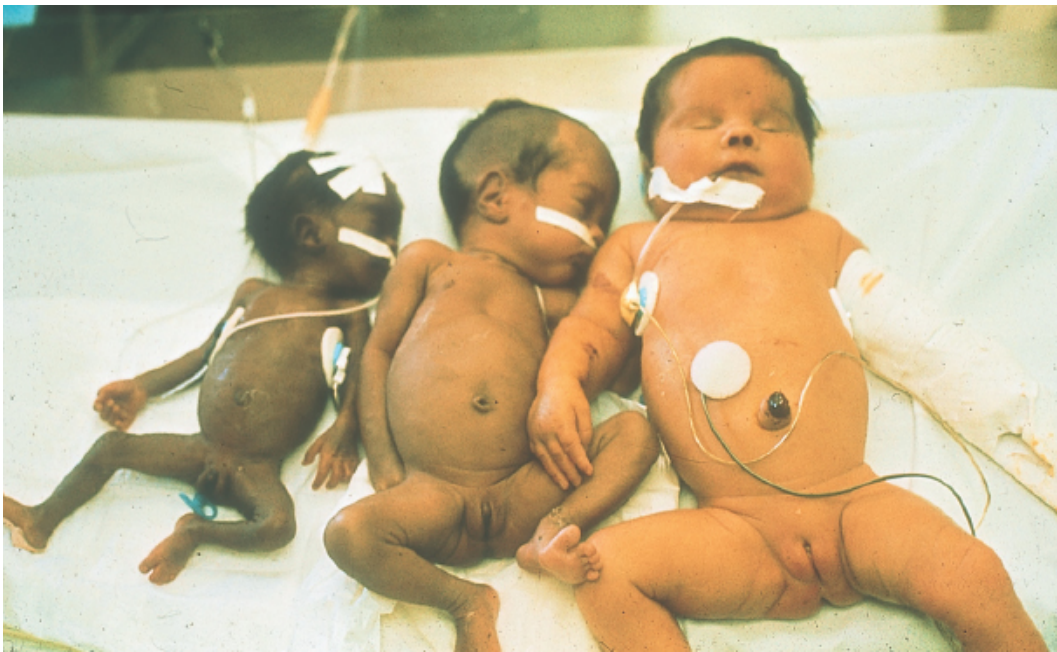

FIGURE 25-16. Infants who are small, average, and large for their gestational age. (Reprinted from Korones SB. *High-Risk Newborn Infants: The Basis for Intensive Nursing Care*. 4th ed. CV Mosby; 1986. Copyright © 1986 Elsevier. With permission.)

General Survey.

During the first day of life, newborns should have a comprehensive examination. Wait until 1 or 2 hours after a feeding, when the baby is most responsive, and ask the parents to remain in the room. Follow the sequence shown in [Box 25-6](#) on p. 946.

Observe the undressed newborn. Note the newborn's color, size, body proportions, nutritional status, and posture, as well as respirations and movements of the head and extremities. Most normal, full-term newborns lie

in a symmetric position, with the limbs semi-flexed and the legs partially abducted at the hip.

In *breech babies* (buttock first), the knees are flexed in utero; in a *frank breech baby*, the knees are extended in utero. In both, the hips are flexed.

Note the baby's spontaneous motor activity with flexion and extension alternating between the arms and legs. The fingers are usually flexed in a tight fist but may extend in slow posturing movements. You will observe brief tremors of the body and extremities during vigorous crying, and even at rest.

By 4 days after birth, tremors at rest signal central nervous system disease from various possible causes, ranging from asphyxia to drug withdrawal.

Somatic Growth. Tables on the World Health Organization (WHO) website (<https://www.who.int/childgrowth/standards>) show norms for height, weight, BMI (starting age 2 years), and head circumference. Compare body proportions with age-specific norms because *they change dramatically as children grow*.

Measurement of growth is one of the most important indicators of infant health. Deviations may provide an early indication of an underlying problem. Compare growth parameters with respect to normal values for age and sex, as well as prior readings on the same child, to assess trends. Confirm abnormalities in somatic growth by repeat measurement to account for potential measurement error. Measure growth parameters carefully using consistent technique and, optimally, the same scales to measure height and weight.

Variations beyond two standard deviations for age or above the 95th percentile or below the 5th percentile are indications for more detailed evaluation. These deviations may be the first and only indicators of a variety of chronic childhood diseases (see examples in <https://www.who.int/childgrowth/standards>).

The most important tools for assessing somatic growth are the growth charts which are published by the National Center for Health Statistics (www.cdc.gov/nchs)²⁷ and also the WHO (<https://www.who.int/childgrowth/standards>).²⁸ All charts include height, weight, and head circumference for children up to 36 months and height and weight for children 2 to 18 years. Charts plotting weight by length as well as BMI are also available. These growth charts have percentile lines indicating the percentage of normal children above and below the child's measurement by chronologic age. Comparison with normal standards is essential because growth velocity is normally less during the second year than during the first year. Special growth charts are available for use in infants born prematurely (to correct for the level of prematurity).

Growth charts are also available for children with specific conditions such as Down syndrome or Turner syndrome.

Although many healthy infants cross percentiles on growth charts, a sudden or significant change in growth may indicate systemic disease due to various possible organ systems or inappropriate excess weight gain usually due to overfeeding.

Abnormalities that can cause deviation from normal growth patterns include chronic childhood disease or prematurity.

The AAP, National Institutes of Health (NIH), and CDC now recommend that clinicians use the 2006 WHO international growth charts for children 0 to 23 months of age.²⁷ CDC growth charts should be used in the United States to assess growth in children 2 to 19 years of age.

Length. For children younger than age 2 years, measure body length by placing the child supine on a measuring board or in a measuring tray, as shown in [Figure 25-17](#). Direct measurement of the infant using a tape measure is inaccurate unless an assistant holds the child still with hips and knees extended. Velocity growth curves are helpful for older children, especially those who are suspected of having endocrine disorders.



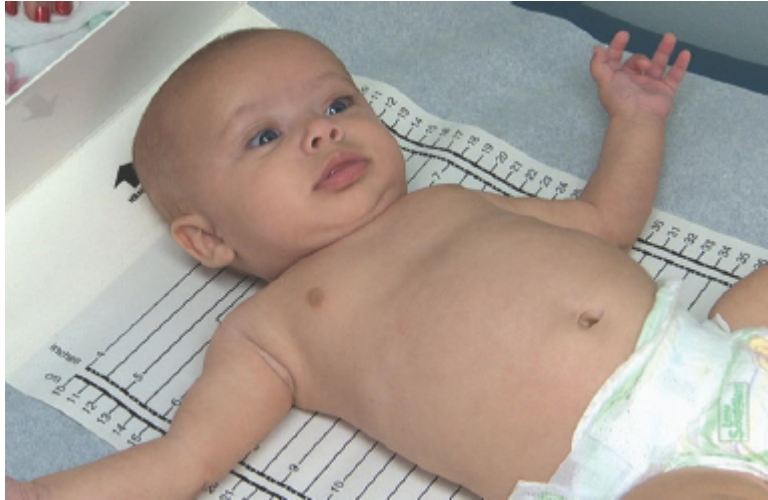

FIGURE 25-17. Accurate length measurement requires careful assistance.

Reduced growth velocity, shown by a drop in height percentile on a growth curve, may signify a chronic childhood condition.

Chronic childhood conditions of many types can cause reduced length or height. Some important ones include neurologic, renal, cardiac, gastrointestinal, and endocrine disorders.

Weight. Weigh infants directly with an infant scale. Infants should be weighed naked or be clothed only in a diaper. It is particularly important to use the same scale as used previously if at all possible.

Failure to thrive is defined as: (a) growth <5th percentile for age; (b) drop >two quartiles in 6 months; or (c) weight for length <5th percentile. Causes include psychosocial and family conditions and a variety of gastrointestinal, neurologic, cardiac, endocrine, renal, and other diseases.

Head Circumference. The head circumference should always be measured during the first 2 years of life, but measurement can be useful at any age to assess growth of the head (Fig. 25-18). The head circumference in infants reflects the rate of growth of the cranium and the brain.



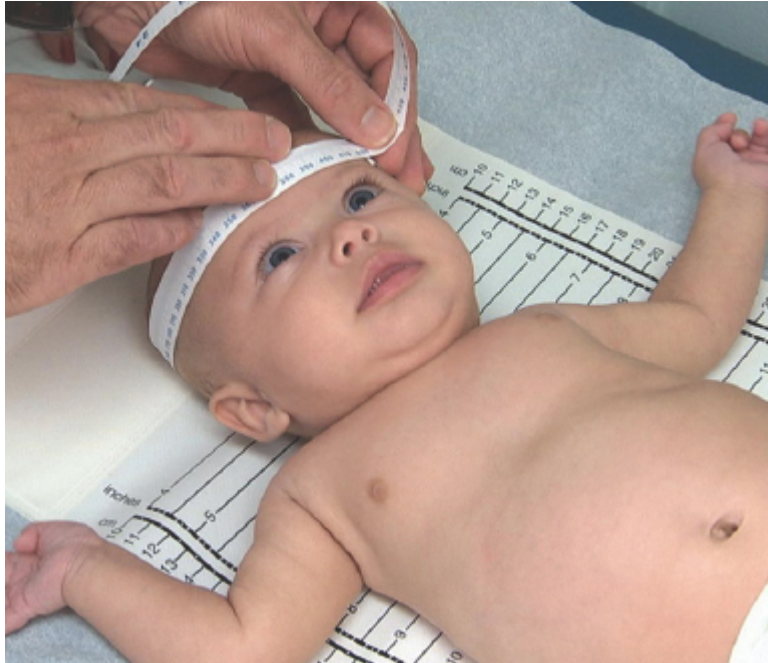

FIGURE 25-18. Head circumference is a vital metric during early childhood.

A small head size is called *microcephaly*, which may be familial or due to chromosomal abnormalities, congenital infections, maternal metabolic disorders, and neurologic insults. Microcephaly may also result from premature closure of the sutures.

An abnormally large head size (>95th percentile or 2 standard deviations above the mean) is *macrocephaly*, which may result from hydrocephalus, intracranial hemorrhage, or rare causes like brain tumor or inherited syndromes. Familial *megaloencephaly* (large head) is a benign familial condition.

Vital Signs. Measure the infant's vital signs—blood pressure, pulse rate, respiratory rate, and temperature. Pediatric clinicians also assess pain regularly, using standardized pain scales. Another measure that can be helpful is the capillary refill time.

See pain severity assessment in [Chapter 8, General Survey, Vital Signs, and Pain](#), p. 234.

Blood Pressure. Systolic blood pressure gradually increases throughout childhood. For example, normal systolic pressure in males is about 70 mm Hg at birth, 85 mm Hg at 1 month, and 90 mm Hg at 6 months.

Although obtaining accurate blood pressure readings in infants is challenging (Fig. 25-19), this measurement is nevertheless important for some high-risk infants. Blood pressure measurements should be routinely performed after age 3 years. An automatic cuff is an alternative to a manual blood pressure cuff. For either method, using an accurate cuff size for age and placement are critical for obtaining accurate blood pressure readings.



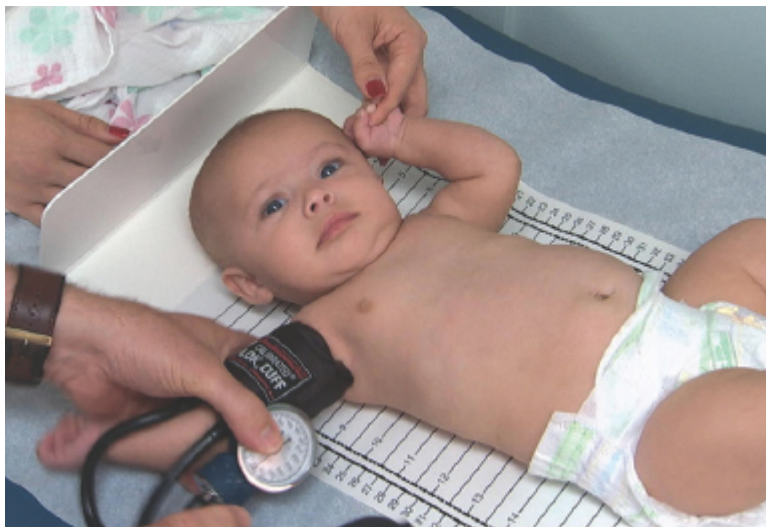

FIGURE 25-19. Practice is required to accurately measure blood pressure in early childhood.

See pages 1006–1007 for more on blood pressure cuff size and placement for children.

You will need your skills in distraction or play to perform blood pressure measurements on infants. With some practice, it is possible to calm and distract infants and obtain blood pressure readings at the same time.

The AAP has updated guidelines for screening and management of elevated blood pressure in children and adolescents, although these guidelines cover children who are 1 years and older.²⁹ Normal blood pressure values for the newborn period and for infants below 1 year tend to be extrapolated from

studies of infants 1 year and older and from relatively small studies of blood pressure in newborns.

Causes of sustained hypertension in newborns include renal artery disease (stenosis, thrombosis), congenital renal malformations, and coarctation of the aorta.

Pulse Rate. The heart rate of infants is more sensitive to the effects of illness, exercise, and emotion than that of adults (Box 25-12).

While sinus tachycardia may be extremely rapid, a pulse rate that is too rapid to count (usually >220/min in infants) may indicate paroxysmal supraventricular tachycardia (PSVT).

Box 25-12. Heart Rates of Healthy Children from Birth to 1 Year³⁰

Age	Average Heart Rate (per minute)	Range (1st to 99th percentile) per minute
Birth–1 month	140	90–165
1–6 months	130	80–175
6–12 months	115	90–170

Bradycardia may be from drug ingestion, hypoxia, intracranial or neurologic conditions, or, rarely, cardiac dysrhythmia such as heart block.

See Table 25-1, Abnormalities in Heart Rhythm and Blood Pressure, p. 1062.

You may have trouble obtaining an accurate pulse rate in a squirming infant. Palpate the femoral arteries in the inguinal area or the brachial arteries in the antecubital fossa or auscultate the heart.

Respiratory Rate. As with heart rate, the respiratory rate in infants has a greater range and is more responsive to illness, exercise, and emotion than that of adults or older children. The rate of respirations per minute ranges between

30 and 68 in the newborn (1st and 99th percentiles) and between 25 and 60 per minute in infants 6 to 12 months of age.³⁰

Extremely rapid and shallow respiratory rates are seen in newborns with cyanotic cardiac disease and right-to-left shunting, metabolic acidosis, and pulmonary diseases, and can be seen in infants with neurologic diseases.

The respiratory rate may vary considerably from moment to moment in the newborn, with alternating periods of rapid and slow breathing (called “*periodic breathing*”). The respiratory pattern should be observed for at least 60 seconds to assess both the rate and the pattern. The sleeping respiratory rate is most reliable. Respiratory rates during active sleep compared with quiet sleep may be up to 10 breaths per minute faster. In infancy and early childhood, diaphragmatic breathing is predominant; thoracic excursion is minimal.

Fever can raise respiratory rates in infants by up to 10 respirations per minute for each degree centigrade of fever.

Commonly accepted cutoffs for defining *tachypnea* are >60/min from birth to 2 months, and >50/min from 2 to 12 months.

Tachypnea and increased respiratory effort in an infant can be signs of upper respiratory conditions and of lower respiratory disease such as bronchiolitis or pneumonia.

Temperature. Body temperature in infants and children is less constant than in adults. The average rectal temperature is higher in infancy and early childhood, usually above 99°F (37.2°C) until after age 3 years. Body temperature fluctuates during a single day with vigorous activity and ambient temperature. Two standard deviations above the mean for infants below 1 month is 38.0°C³¹; thus pediatric clinicians often define fever in an infant below 3 months as having a temperature above 38.0°C.

Because fever is so common in infants and children, obtain an accurate body temperature when you suspect infection. Rectal temperatures are the most accurate for infants. Axillary and thermal-tape skin temperature recordings in infants and children are inaccurate. Auditory canal temperatures are accurate.

Fever (>38°C or >100.4°F) in infants younger than age 2 to 3 months may be a sign of serious infection or disease and is an emergency. Potentially sick febrile infants under 3 months of age may have serious bacterial infection and should have temperatures assessed using a rectal thermometer.

The technique for obtaining a rectal temperature is relatively simple. One method is illustrated in [Figure 25-20](#). Place the infant prone, separate the buttocks with the thumb and forefinger on one hand and with the other hand gently insert a well-lubricated rectal thermometer to a depth of 2 to 3 cm. Keep the thermometer in place for at least 2 minutes.



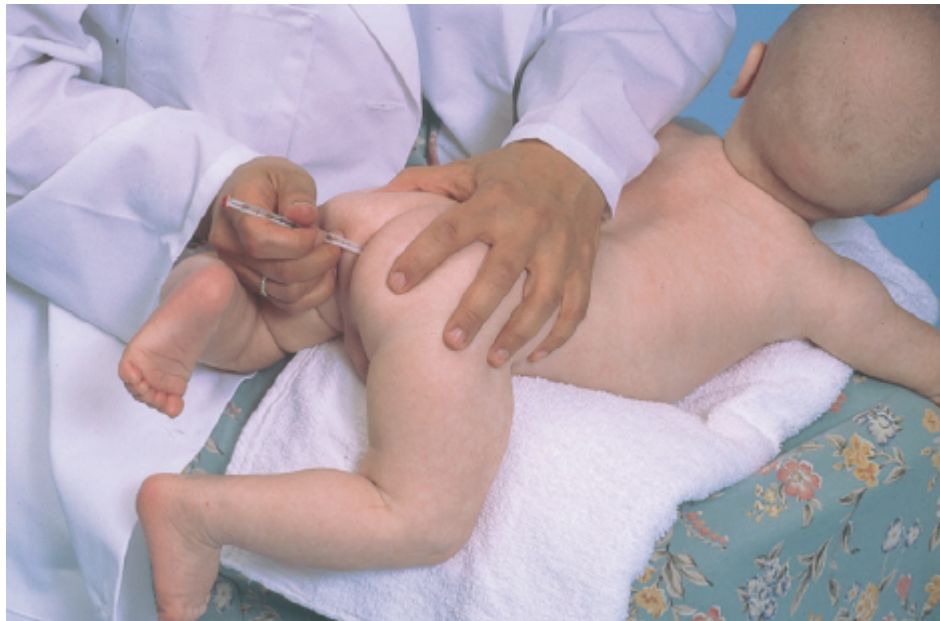

FIGURE 25-20. Rectal thermometers are the most accurate tool for infants.

Excessive bundling of infants may elevate skin temperature but not usually core temperature, although temperature readings should be repeated in an infant who is over-bundled.

Temperature instability (either high or low temperature) in a newborn may result from sepsis, metabolic abnormality, or other serious conditions. Older infants rarely manifest temperature instability.

Capillary Refill Time. Although it is not a vital sign, the *capillary refill time* (CRT) can be a helpful measure as a “red flag” indicator of a potentially serious condition among sick infants and young children. It has high specificity though varying and often low sensitivity as a tool to help discern seriousness of illness in a sick child.³²

Press the infant or child’s finger for 5 seconds with moderate pressure and use a watch to time the number of seconds it takes for the finger to regain its original color. Normally, CRT is less than 2 seconds in children older than 1 week of age and a CRT over 3 to 4 seconds is considered prolonged.

A prolonged CRT in a sick infant or young child is a nonspecific “red flag” for potentially serious condition such as dehydration, urinary tract infection, and other serious infections.

Skin

Inspection. Examine the skin of the newborn or infant carefully to identify both normal markings and potentially abnormal ones. The photos on pp. 953–954 demonstrate normal markings. The newborn’s skin has a unique characteristic *texture* and *appearance*. The texture is soft and smooth because it is thinner than the skin of older children. Within the first 10 minutes after birth a normal newborn progresses from slight *cyanosis* (“bluish”) to pinkness. Some premature infants will be intensely *erythematous* (red).

Some newborns with polycythemia have a “ruddy” or purplish color.

At birth, there is a fine, downy growth of hair called *lanugo* over the entire body, especially the shoulders and back. This hair is shed within the first few weeks. Lanugo is prominent in premature infants. Hair thickness on the head varies considerably among newborns and is not predictive of later hair growth. All of the original hair is shed within months and is replaced with a new crop, sometimes of a different color.

Inspect the newborn closely for a series of common skin conditions. At birth, a cheesy white material called *vernix caseosa*, composed of water, proteins and lipids, covers the body and forms a barrier against maceration and

infection and moisturizes the fetus to pass through the birth canal. Some newborns have *edema* over their hands, feet, lower legs, pubis, and sacrum; this disappears within a few days. Superficial desquamation of the skin is often noticeable 24 to 36 hours after birth, particularly in post term babies (>40 weeks' gestation), and it can last for 7 to 10 days.

Both erythema toxicum and pustular melanosis may appear similar to the pathologic vesiculopustular rash of herpes simplex or *Staphylococcus aureus* skin infection.

Note any signs of trauma from the birth process and the use of forceps or suction; these signs disappear but should prompt a careful neurologic examination.

Midline hair tufts over the lumbosacral spine region suggest a possible spinal cord defect.

Vasomotor Changes. Vasomotor changes in the dermis and subcutaneous tissue—a response to cooling or chronic exposure to radiant heat—can produce a lattice-like, bluish mottled appearance (*cutis marmorata*), particularly on the trunk, arms, and legs. This response to cold may last for months in normal infants. *Cutis marmorata* is a common, benign vascular condition, frequent among premature infants, in which the skin shows a red/blue or purplish mottled lacy blood vessel pattern that is temporary and resolves with warming.

Pigmentation. The amount of melanin in the skin of newborns varies, affecting *pigmentation*. Some infants who will eventually have dark skin may have a lighter skin color initially, except in the nail beds, genitalia, and ear folds which are dark at birth. A dark or bluish pigmentation over the buttocks and lower lumbar regions is common in newborns of African, Asian, Hispanic, and Mediterranean descent. These areas, called *congenital dermal melanocytosis*, result from pigmented cells in the deep layers of the skin; they become less noticeable with age and usually disappear during childhood. *Document these pigmented areas to avoid later concern about bruising.*

Pigmented light-brown lesions (<1 to 2 cm at birth) are *café-au-lait spots*. Isolated lesions have no significance, but multiple

lesions with sharp borders may suggest neurofibromatosis.

See Table 25-2, Common Skin Rashes and Skin Findings in Newborns and Infants, p. 1063.

Cyanosis. Observe the infant carefully for any cyanosis. Recognizing minimal degrees of cyanosis requires care. Look inside the body (i.e., the inside of the mouth, the tongue, or the conjunctivae) in addition to assessing skin color. *Acrocyanosis*, a blue cast to the hands and feet when exposed to cold (see p. 959), is very common in newborns for the first few days and may recur throughout early infancy. *Central cyanosis* is present if in addition to the hands and feet, the lips, tongue, and sublingual tissues are also involved.

If acrocyanosis does not disappear within 8 hours or with warming, cyanotic congenital heart disease should be considered.

See discussion of central cyanosis on p. 973.

Occasionally in newborns, a remarkable color change (*harlequin dyschromia*) appears with transient cyanosis of one-half of the body or one extremity, presumably from temporary vascular instability.

Jaundice. Normal “physiologic” jaundice, which occurs in half of all newborns, appears on the second or third day, peaks at about the fifth day, and usually disappears within a week (although it may persist longer in breastfed infants). Newborn jaundice appears to progress from head to toe, with more intense jaundice on the upper body and less intense yellow color in the lower extremities.

A common and nonpathologic type of jaundice during the first couple of weeks is breastfeeding jaundice, which should completely resolve around 10 to 14 days of life. Persistent jaundice requires evaluation. A physical examination cannot reliably predict the level of bilirubin.

Jaundice within the first 24 hours of birth may be from hemolytic disease of the newborn which is always pathologic. Late-appearing jaundice or jaundice that persists beyond 2 to 3 weeks should raise suspicions of biliary obstruction or liver disease.

Carefully examine and touch the newborn's skin to assess the level of jaundice. Jaundice is best seen in natural daylight rather than artificial light. To detect jaundice, apply pressure to the skin (Fig. 25-21) to press out the normal pink or brown color. A yellowish “blanching” indicates jaundice.

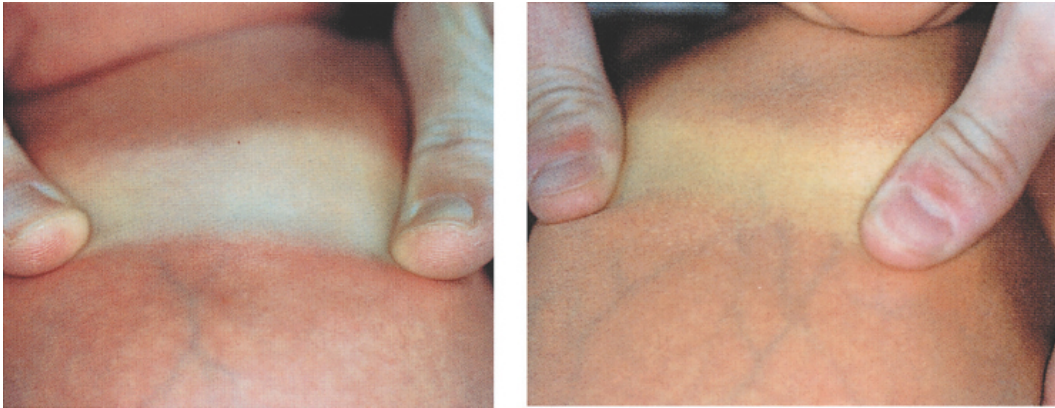

FIGURE 25-21. Pressing the red color from the skin allows better recognition of the yellow of normal skin (**left**) or jaundice (**right**). (From Fletcher M. *Physical Diagnosis in Neonatology*. Lippincott-Raven; 1998.)

Vascular Markings. A common, benign *vascular marking* is the “salmon patch” (also known as nevus simplex, “flame nevi,” telangiectatic nevus, or capillary hemangioma). These flat, irregular, light pink patches (see p. 960) are most often seen on the nape of the neck (“stork bite”), upper eyelids, forehead, or upper lip (“angel kisses”). They are not true nevi but result from distended capillaries. They often disappear by 1 year of age and are covered by the hairline.

A unilateral dark, purplish lesion, or “port wine stain” over the distribution of the ophthalmic branch of the trigeminal nerve may be a sign of *Sturge–Weber syndrome*, which is associated with seizures, hemiparesis, glaucoma, and mental retardation.

Palpation. Palpate the newborn or infant's skin to assess the degree of hydration, or turgor. Roll a fold of loosely adherent skin on the abdominal wall between your thumb and forefinger to determine its consistency. The skin in well-hydrated infants returns to its normal position immediately upon release. Delay in return is a phenomenon called “tenting” and usually occurs in children with significant dehydration.

Significant edema of the hands and feet of a newborn girl may be suggestive of Turner syndrome. Other features such as a webbed neck would reinforce this diagnosis.

Dehydration is common in infants. Usual causes are insufficient intake or excess loss of fluids from diarrhea.

You should be able to identify four common dermatologic conditions in newborns—*miliaria rubra*, *erythema toxicum*, *pustular melanosis*, and *milia*—which are shown on p. 960. None of these is clinically significant (Box 25-13).

Box 25-13. Newborn Skin Findings

Finding/Description

Common Nonpathologic Conditions

Acrocyanosis

This bluish discoloration usually appears in the palms and soles. *Cyanotic congenital heart disease can present with severe acrocyanosis, which persists despite warming.*



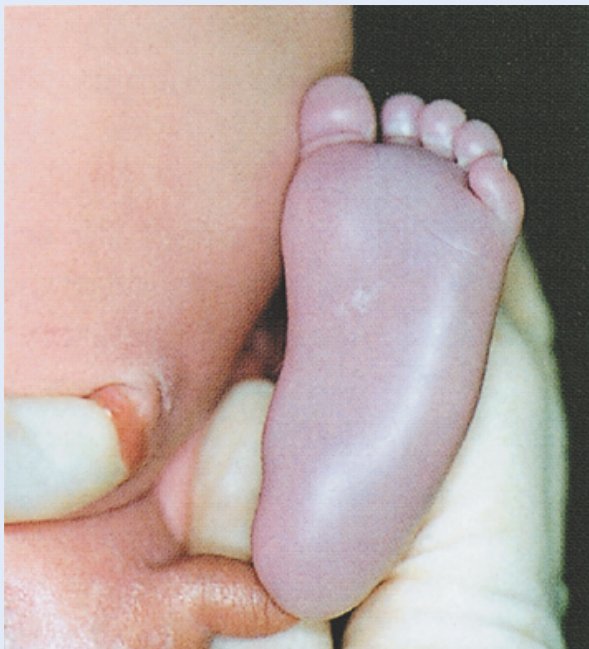

Finding/Description

Jaundice

Physiologic jaundice occurs during days 2–5 of life and progresses from head to toe as it peaks. *Extreme jaundice may signify a hemolytic process or biliary or liver disease.*



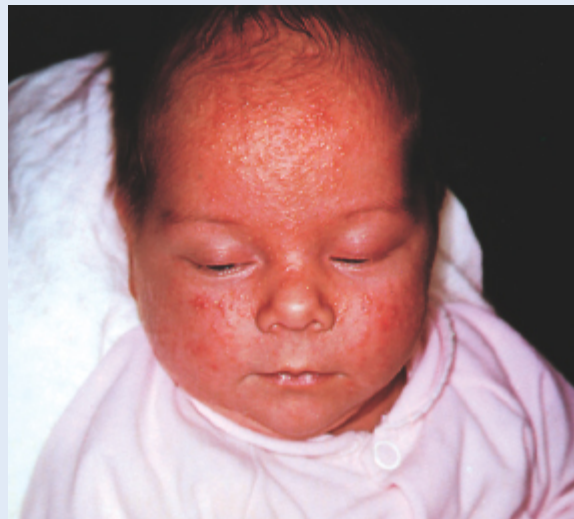

Common Benign Rashes

Miliaria Rubra

Scattered erythematous papules, vesicles, or pustules, usually on the face, neck and trunk, result from obstruction of the sweat gland ducts; this condition disappears spontaneously within weeks.



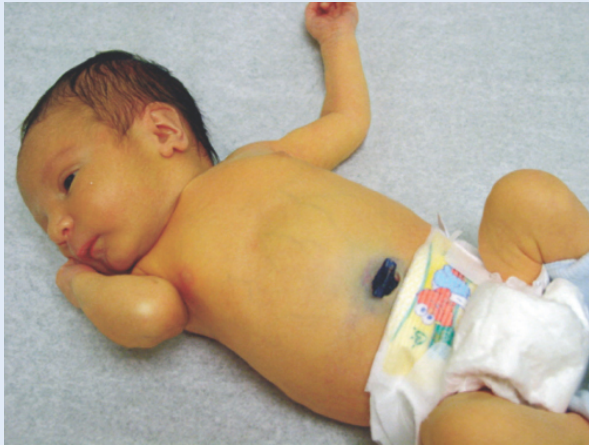

Erythema Toxicum

Usually appearing on days 2–3 of life, this rash consists of erythematous macules with central pinpoint pustules on an erythematous base, scattered diffusely over the entire body. These lesions are of unknown etiology but disappear within 1 week of birth.



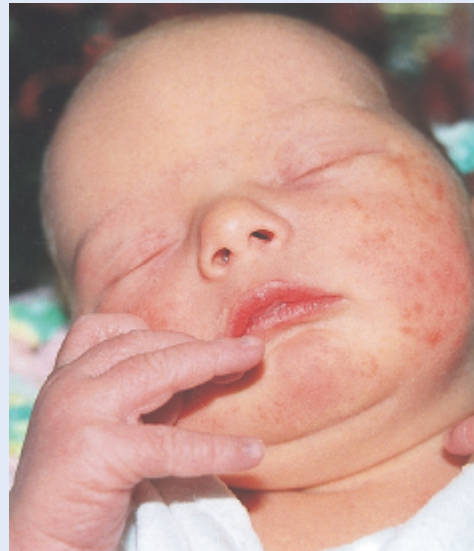

Transient Neonatal Pustular Melanosis

Seen more commonly in black infants, the rash presents at birth as some combination of pustules, scale, and hyperpigmented macules. The pustules and scale resolve by around 2 weeks, leaving behind hyperpigmented macules that resolve after several months.



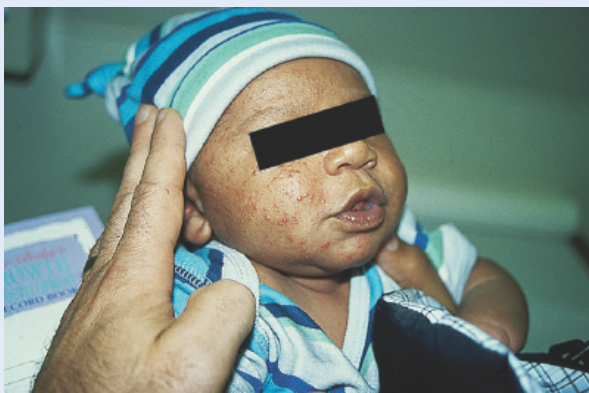

Milia

Pinhead-sized white, pearly papules, without surrounding erythema, on the nose (seen here), chin, and forehead result from retention of sebum in the openings of the sebaceous glands. Although occasionally present at birth, milia usually appear within the first few weeks and disappears over several weeks.



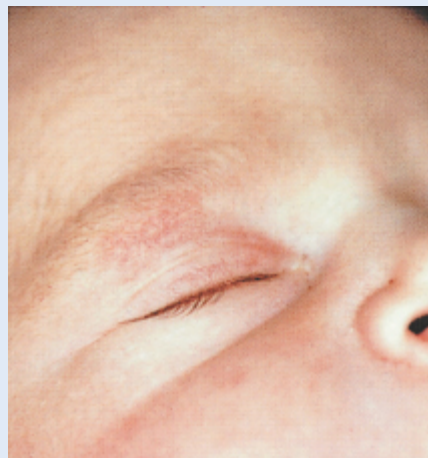

Benign Birthmarks

Eyelid Patch

This birthmark fades, usually within the first year of life.



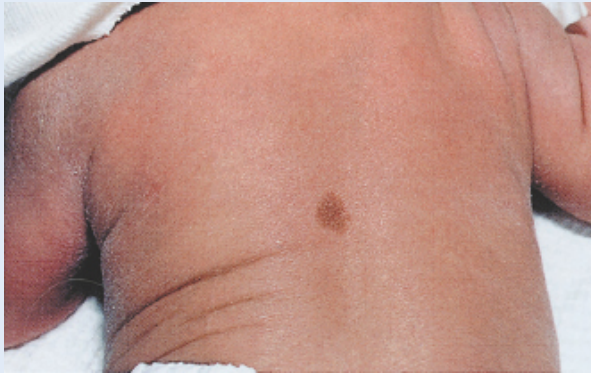

Salmon Patch

Also called the “stork bite,” or “angel kiss,” this splotchy pink mark fades with age.



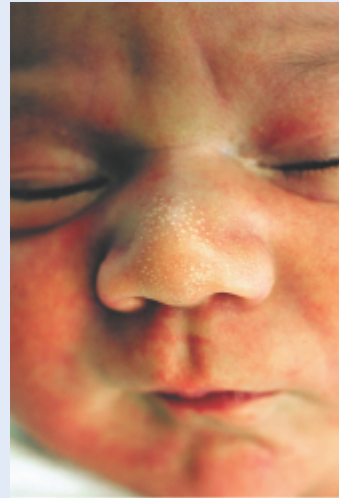

Café-au-lait Spots

These light-brown pigmented lesions usually have borders and are uniform. They are noted in more than 10% of black infants. *If more than five café-au-lait spots exist, consider the diagnosis of neurofibromatosis (see Table 25-2, Common Skin Rashes and Skin Findings in Newborns and Infants, p. 1063).*



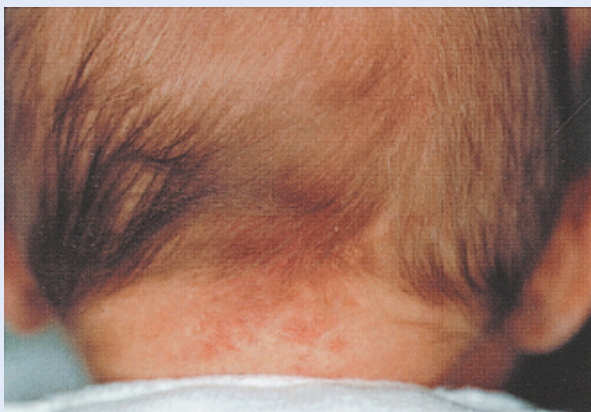

Congenital Dermal Melanocytosis

These are more common among dark-skinned babies. It is important to note them so that they are not mistaken for bruises.



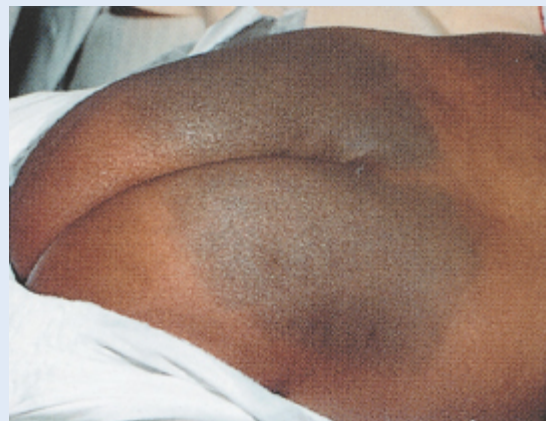

Source of photo: *Jaundice*—From Chung EK et al. *Visual Diagnosis and Treatment in Pediatrics*. 3rd ed. Wolters Kluwer; 2015, Figure 7-7.

Head.

At birth, a baby's head may seem large relative to the body. A newborn's head accounts for one-fourth of the body length and one-third of the body weight; these proportions change, so that by adulthood the head accounts for one-eighth of the body length and about one-tenth of the body weight.

An enlarged posterior fontanelle may be present in congenital hypothyroidism.

Delayed closure of the fontanelles is usually a normal variant, but can be due to hypothyroidism, megaloccephaly, increased intracranial pressure, or rickets.

Sutures and Fontanelles. Membranous tissue spaces called *sutures* separate the bones of the skull from one another. The areas where the major sutures intersect in the anterior and posterior portions of the skull are known as *fontanelles*. The *anterior fontanelle* at birth measures 4 to 6 cm in diameter. In about 80% of infants the anterior fontanelle will close by 18 months of age, and in about 90% by 22 months.³³ The *posterior fontanelle* measures 1 to 2 cm at birth and usually closes by 2 months. Overlap of the cranial bones at the sutures at birth, called *molding*, results from passage of the head through the birth canal; it disappears within 2 days.

A bulging, tense fontanelle is observed in infants with *increased intracranial pressure*, which may be caused by *bleeding, central nervous system infections, neoplastic disease, or hydrocephalus*.

See Table 25-5, Abnormalities of the Head, p. 1066.

Examine the *sutures* and *fontanelles* carefully (Fig. 25-22). On palpation, the sutures feel like ridges and the fontanelles like soft concavities.

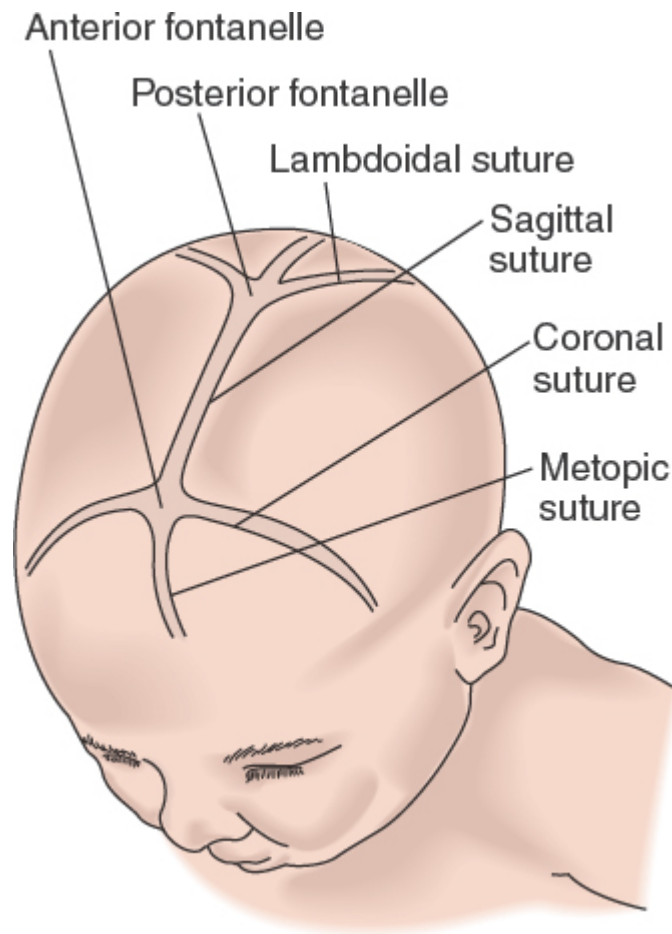

FIGURE 25-22. Sutures and fontanelles.

Early closure of the fontanelles can be due to developing *microcephaly* or to *craniosynostosis* or some *metabolic abnormalities*.

Carefully examine the fontanelle, because its fullness reflects *intracranial pressure*. Palpate the fontanelle while the baby is sitting quietly or being held upright. Clinicians often palpate the fontanelles early in the examination. In normal infants, the anterior fontanelle is soft and flat. A full anterior fontanelle with increased intracranial pressure is seen when a baby cries or vomits. Pulsations of the fontanelle reflect the peripheral pulse and are usually completely normal (and parents often inquire about them).

Learn to palpate the fontanelle because a bulging fontanelle is concerning for increased intracranial pressure and a depressed fontanelle may suggest

dehydration.

A depressed anterior fontanelle may be a sign of *dehydration*.

Inspect the scalp veins carefully to assess for dilatation.

Dilated scalp veins are indicative of long-standing *increased intracranial pressure*.

Skull Symmetry and Head Circumference. Carefully assess *skull symmetry* (Fig. 25-23). The premature infant's head at birth is relatively long in the occipitofrontal diameter and narrow in the bitemporal diameter (*dolichocephaly*). Usually, the skull shape normalizes within 1 to 2 years.



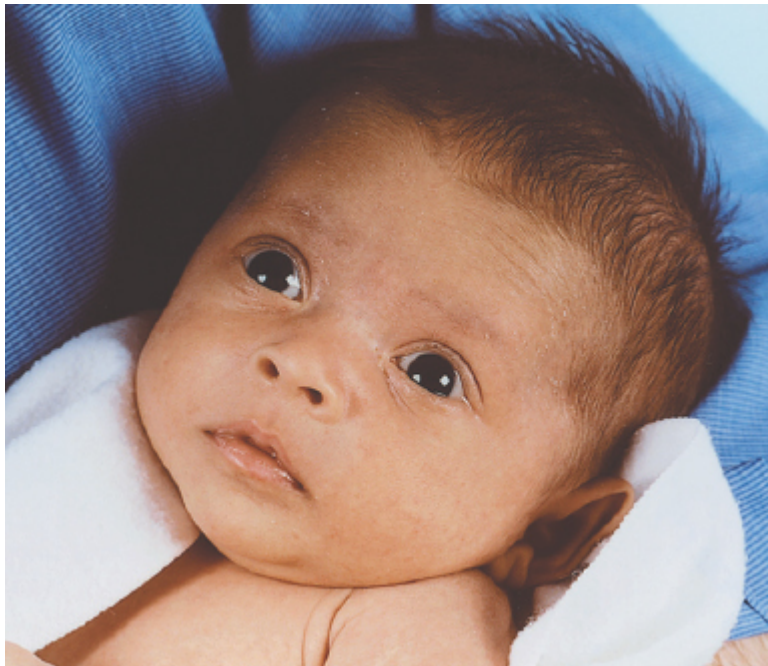

FIGURE 25-23. Skull shape and symmetry should be assessed.

A common type of localized swelling of the scalp is a *cephalohematoma*, caused by subperiosteal hemorrhage from the trauma of birth. This swelling does not cross over suture lines and resolves within 3 weeks.

See [Table 25-5](#), Abnormalities of the Head, p. 1066.

Various conditions can cause asymmetry; some are benign, while others reflect underlying pathology. Look for asymmetric head swelling. A useful strategy is to inspect the baby's head from the top. Pick up the infant and examine the skull shape from behind.

A newborn's scalp may be swollen over the occipitoparietal region. This is called *caput succedaneum* and results from capillary distention and extravasation of blood and fluid resulting from the vacuum effect of rupture of the amniotic sac. This swelling *typically crosses suture lines* and resolves in 1 to 2 days.

Asymmetry of the cranial vault (*positional plagiocephaly*) occurs when an infant lies mostly on one side, resulting in a flattening of the parieto-occipital region on the dependent side and a prominence of the frontal region on the *ipsilateral side*. It disappears as the baby becomes more active and spends less time in one position, and symmetry is almost always restored.

Interestingly, the current trend to have newborns sleep on their backs to reduce the risk for sudden infant death syndrome (SIDS) has resulted in more cases of positional plagiocephaly (Fig. 25-24). This condition can be prevented by frequent repositioning (providing “tummy time” when the infant is awake).

Plagiocephaly may also reflect pathology such as *torticollis* from injury to the sternocleidomastoid muscle at birth or *lack of stimulation* of the infant.

Measure the head circumference (p. 953) to detect abnormally large head size (*macrocephaly*) or small head size (*microcephaly*), both of which may signify an underlying disorder affecting the brain.



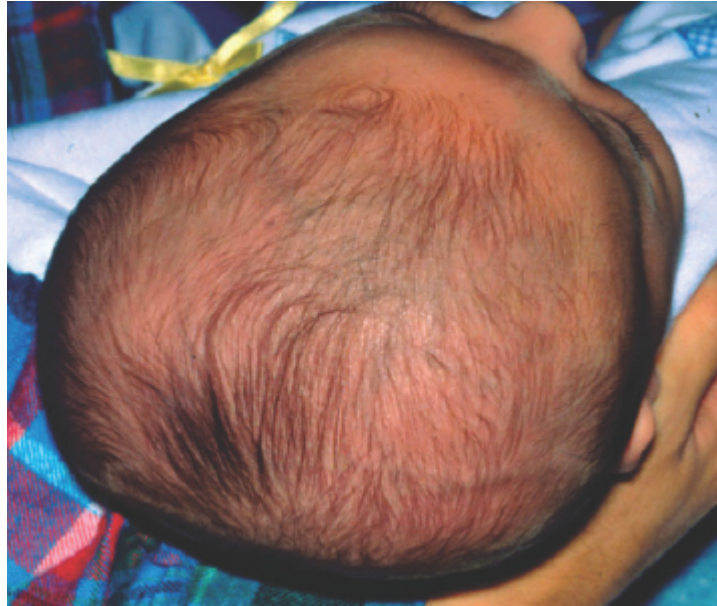

FIGURE 25-24. Careful assessment may reveal plagiocephaly.

Palpate along the suture lines. A raised, bony ridge at a suture suggests craniosynostosis.

Premature closure of cranial sutures causes *craniosynostosis* (p. 1066) and an abnormally shaped skull. *Sagittal suture* synostosis causes a narrow head from lack of growth of the parietal bones.

Palpate the infant's skull with care. The cranial bones generally appear “soft” or pliable; they will normally become firmer with increasing gestational age.

In *craniotabes*, the cranial bones feel springy. Craniotabes can result from increased intracranial pressure, as with *hydrocephaly*, metabolic disturbances such as rickets, and infection such as congenital syphilis.

Examine the chin—an abnormally small chin is called *micrognathia* or *mandibular hypoplasia*.

Micrognathia may also be part of a syndrome, such as the Pierre Robin syndrome.

Facial Symmetry. Check the *face* of infants for symmetry.

Asymmetry of the face may reflect facial nerve palsy. If noted at birth, this may be due to congenital disorders or birth trauma; new onset in infancy may result from infection or other causes.

Examine the face for an overall impression of the *facies*; it is helpful to compare with the face of the parents. A systematic assessment of a child with abnormal-appearing facies can identify specific syndromes.³⁴ Box 25-14 describes steps for evaluating facies.

Box 25-14. Evaluating a Newborn or Child with Possible Abnormal Facies

Carefully review the history, especially:

- Family history
- Pregnancy
- Perinatal history

Note abnormalities on other parts of the physical examination, especially:

- Growth
- Development
- Other dysmorphic somatic features

Perform measurements (and plot percentiles), especially:

- Head circumference
- Height
- Weight

Consider the three mechanisms of facial dysmorphogenesis:

- Deformations from intrauterine constraint
- Disruptions from amniotic bands or fetal tissue
- Malformations from intrinsic abnormality in face/head or brain

Examine the parents and siblings:

- Similarity to a parent may be reassuring (e.g., large head) but may also be an indication of a familial disorder

Try to determine whether the facial features fit a recognizable syndrome, comparing with:

- References (including measurements) and pictures of syndromes
- Tables/databases of combinations of features

Most developmental and genetic syndromes with abnormal facies also have other abnormalities in other organ systems.

An infant with congenital hypothyroidism may have coarse facial features and other abnormal facial features (see Table 25-6,

Diagnostic Facies in Infancy and Childhood, pp. 1067–1068).

A child with abnormal shape or length of palpebral fissures:

- Upslanting (*Down syndrome*)
- Downslanting (*Noonan syndrome*)
- Short (fetal alcohol effects)

See Table 25-6, Diagnostic Facies in Infancy and Childhood, pp. 1067–1068.

Chvostek Sign. Percuss the cheek to check for *Chvostek sign*, which is present in some metabolic disturbances and occasionally in normal infants. Percuss at the top of the cheek just below the zygomatic bone in front of the ear, using the tip of your index or middle finger.

A positive Chvostek sign produces facial grimacing caused by repeated contractions of the facial muscles. Chvostek sign is noted in cases of *hypocalcemic tetany*, *tetanus*, and *tetany due to hyperventilation*.

Eyes

Inspection. Newborns keep their eyes closed except during brief awake periods. If you attempt to separate their eyelids, they will tighten them even more. Bright light causes infants to blink, so use subdued lighting. Awaken the baby gently and support the baby in a sitting position; often the eyes will open.

A newborn who truly cannot open an eye (even when awake and alert) may have *congenital ptosis*. Causes may include birth trauma and third cranial nerve palsy.

To examine the eyes of infants and young children, use some tricks to encourage cooperation. Small colorful toys without sounds are useful as fixation devices in examining the eyes.

Subconjunctival hemorrhages are common in neonates born via vaginal delivery.

Newborns may look at your face and follow a bright light if you catch them during an alert period. Some newborns can follow your face and turn their heads 90° to each side.

Nystagmus (wandering or shaking eye movements) persisting after a few days or persisting after the maneuver described on the left may indicate *poor vision* or *central nervous system disease*.

Examine infants for *eye movements*. Hold the baby upright, supporting the head. Rotate yourself with the baby slowly in one direction. This usually causes the baby's eyes to open, allowing you to examine the sclerae, pupils, irises, and extraocular movements (Fig. 25-25). The baby's eyes gaze in the direction you are turning. When the rotation stops, the eyes look in the opposite direction, after a few nystagmoid movements.



FIGURE 25-25. Carefully assess gaze and eye movements.

If a newborn fails to gaze at you and follow your face during alert periods, pay particular attention to the rest of the ocular

examination. The newborn may have *visual impairment* from congenital cataracts or other disorders.

During the first 10 days of life, the eyes may stare in one direction if just the head is turned without moving the body (*doll's eye reflex*).

Alternating convergent or divergent *strabismus* persisting beyond 3 months, or persistent strabismus of any type, may indicate *ocular motor weakness* or another abnormality in the visual system.

During the first few months of life, some infants have intermittent crossed eyes (*intermittent alternating convergent strabismus*, or *esotropia*) or laterally deviated eyes (*intermittent alternating divergent strabismus*, or *exotropia*). These generally resolve.

Look for abnormalities or congenital problems in the *sclera* and *pupils*. Subconjunctival hemorrhages are common in newborns and resolve within a couple of weeks. The eyes of many newborns are edematous from the birth process.

Colobomas are missing sections of tissue in the eye (e.g., in the iris alone or iris plus retina). These may be seen with the naked eye and represent defects in the iris and may be associated with vision loss.

Observe pupillary reactions by response to light or by covering each eye with your hand and then uncovering it. Although there may be initial asymmetry in the size of the pupils, over time they should be equal in size and reaction to light.

Inspect the irises carefully for abnormalities.

Brushfield spots (seen with an ophthalmoscope) are a ring of white specks in the iris. Although sometimes present in normal children, these strongly suggest *Down syndrome*.

See [Table 25-7](#), Abnormalities of the Eyes, Ears, and Mouth, p. 1069.

Examine the *conjunctiva* for swelling or redness. Most newborn nurseries use an antibiotic eye ointment to help prevent gonococcal eye infection. This sometimes causes temporary swelling around the eyes.

Persistent ocular discharge and tearing beginning at birth may be from *dacryocystitis* or *nasolacrimal duct obstruction*.

You will not be able to measure the *visual acuity* of newborns or infants. You can use visual reflexes to indirectly assess vision: direct and consensual pupillary constriction in response to light, blinking in response to bright light (*optic blink reflex*), and blinking in response to quick movement of an object toward the eyes.

During the first year of life, visual acuity sharpens as the ability to focus improves (Box 25-15). Infants achieve the visual milestones shown here. Failure to progress along these visual developmental milestones may indicate *delayed visual maturation*.

Acoustic Blink Reflex. The *acoustic blink reflex* is a blinking of the infant's eyes in response to a sudden sharp sound. You can produce it by snapping your fingers or using a bell, beeper, or other noisemaking device approximately 1 foot from the infant's ear. Be sure you are not producing an airstream that may cause the infant to blink (Box 25-16). This reflex may be difficult to elicit during the first 2 to 3 days of life. After it is elicited several times within a brief period, the reflex disappears, a phenomenon known as *habituation*. This crude test of hearing certainly is not diagnostic. Most newborns in the United States undergo hearing screenings, which are mandatory in the majority of states.

Box 25-15. Visual Milestones of Infancy

Birth ³⁵	Blinks, may regard face
1 month	Fixes on objects
1½–2 months	Coordinated eye movements
3 months	Eyes converge, baby reaches toward a visual stimulus
12 months	Acuity around 20/60–20/80

Box 25-16. Signs That an Infant Can Hear

Age	Sign
0–2 months	Startle response and blink to a sudden noise Calming down with soothing voice or music
2–3 months	Change in body movements in response to sound Change in facial expression to familiar sounds Turning eyes and head to sound
3–4 months	Turning to listen to voices and conversation
6–7 months	Appropriate language development

Perinatal problems raising the risk for *hearing defects* include birth weight <1,500 g, anoxia, treatment with potentially ototoxic medications, congenital infections, severe hyperbilirubinemia, and meningitis.

In the absence of universal hearing screening, many children with *hearing deficits* are not diagnosed until 2 years. Clues to hearing deficits include parental concern about hearing, delayed speech, and lack of developmental indicators of hearing shown here.

Ophthalmoscopic Examination. A thorough ophthalmoscopic examination is difficult in young infants but may be needed if ocular or neurologic abnormalities are noted. The cornea can ordinarily be seen at +20 diopters, the lens at +15 diopters, and the fundus at 0 diopters.

Congenital glaucoma may cause cloudiness of the cornea.

For the ophthalmoscopic examination, with the newborn awake and eyes open, examine the *red retinal (fundus) reflex* by setting the ophthalmoscope at 0 diopters and viewing the pupil from about 10 in. Normally, a red or orange color is reflected from the fundus through the pupil.

A dark light reflex can result from cataracts, retinopathy of prematurity, or other disorders. A white retinal reflex (*leukokoria*) is abnormal, and cataract, retinal detachment, chorioretinitis, or retinoblastoma should be suspected.

Occlusion of the red reflex by the lens may represent a cataract.

Examine the optic disc area as you would for an adult. In infants, the optic disc is difficult to visualize but is lighter in color, and there is less macular pigmentation. The foveal light reflection may not be visible.

Papilledema is rare in infants because the fontanelles and open sutures accommodate any increased intracranial pressure, sparing the optic discs.

Small retinal hemorrhages may occur in normal newborns.

Extensive hemorrhages may suggest severe anoxia, subdural hematoma, subarachnoid hemorrhage, or trauma. Beyond the newborn period, retinal hemorrhages may be a sign of nonaccidental trauma (child abuse).

Ears.

The physical examination of the ears of infants can detect abnormalities such as structural problems, otitis media, and hearing loss. The goals are to determine the *position, shape, and features of the ear* and to detect abnormalities. Note ear position in relation to the eyes.

An imaginary line drawn across the inner and outer canthi of the eyes should cross the pinna or auricle; if the pinna is below this line the infant has low-set ears. Draw this imaginary line across the face of the baby on p. 964; note that it crosses the pinna.

Small, deformed, or low-set auricles may indicate associated congenital defects, especially renal disease.

Otoscopic Examination. Otoscopic examination of the newborn's ear can detect only patency of the *ear canal* because accumulated vernix caseosa obscures the tympanic membrane for the first few days of life.

A small skin tag, cleft, or pit found just forward of the tragus represents a remnant of the *first branchial cleft* and usually has no significance. However, occasionally it may also be associated with renal disease and acquired hearing loss if there is a family history of hearing loss.

The infant's ear canal is directed downward from the outside; therefore, pull the auricle gently downward and outward, not upward, for the best view of the eardrum. Once the tympanic membrane is visible, note that the light reflex is diffuse; it does not become cone shaped for several months.

See techniques in the use of an otoscope on p. 1012.

Acute otitis media (see pp. 1012–1013) can occur in infants.

Nose and Sinuses.

Infants are *obligate nasal breathers* and have difficulty breathing through their mouths. The most important component of the examination of the infant nose is to *test for patency of these nasal passages*. You can do this by gently occluding each nostril alternately while holding the infant's mouth closed. This usually will not cause stress because most infants are nasal breathers. Do not occlude both nares simultaneously, as this will cause considerable distress.

The nasal passages in newborns may be obstructed in *choanal atresia*. In severe cases, nasal obstruction can be assessed by attempting to pass a no. 8 feeding tube through each nostril into the posterior pharynx. This is usually done in the delivery room to assess for choanal atresia or other sources of unilateral or bilateral obstruction.

Inspect the nose to ensure that the nasal septum is midline.

At birth, the maxillary and the ethmoid sinuses are present but small and pneumatization occurs over time. Palpation of the sinuses of newborns is not helpful.

Mouth and Pharynx.

Use both inspection with a tongue depressor and flashlight and palpation to inspect the mouth and pharynx (Fig. 25-26). A parent can help you by stabilizing the infant's head and arms. The newborn's mouth is edentulous, and the alveolar mucosa is smooth with finely serrated borders. Occasionally, pearl-like retention cysts are seen along the alveolar ridges and are easily mistaken for teeth; these disappear within 1 or 2 months. Petechiae are commonly found on the soft palate after birth.



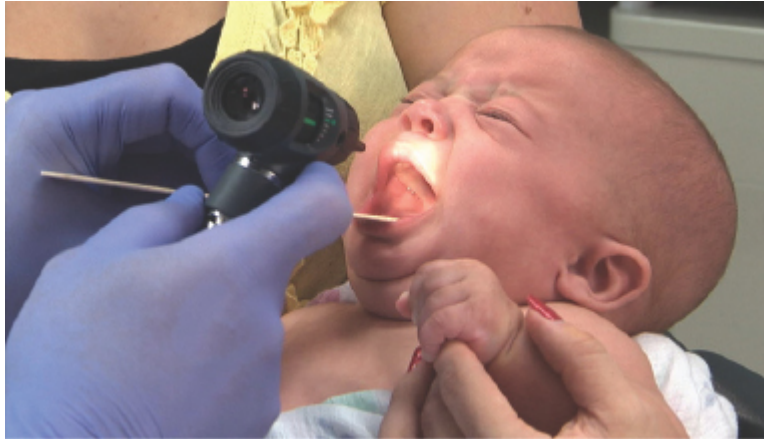

FIGURE 25-26. Parental assistance helps with oral assessment.

Rarely, supernumerary teeth are noted. These are usually dysmorphic and are shed within days but are removed to prevent aspiration.

Palpate the upper hard palate to make sure it is intact. *Epstein pearls*, tiny white or yellow, rounded mucous retention cysts, are located along the posterior midline of the hard palate. They disappear within months.

A congenital fissure of the median line of the palate is a *cleft palate*.

Infants produce little saliva during the first 3 months. Older infants produce a lot of saliva and drool frequently.

Tongue. *Inspect the tongue.* The frenulum varies in tightness; sometimes it extends almost to the tip and other times it is short, limiting protrusion of the tongue (*ankyloglossia* or *tongue tie*).

A prominent, protruding tongue may signal congenital hypothyroidism, Down syndrome, or Beckwith–Wiedemann syndrome.

If associated with hypoglycemia and omphalocele, macroglossia is likely *Beckwith–Wiedemann* syndrome.

You will often see a whitish covering on the tongue. If this coating is from milk, it can be easily removed by scraping or wiping it away. Use a tongue

depressor or your gloved finger to wipe away the coating. If you do use a tongue depressor, be careful to not stick it too deep into the infant's mouth or you will elicit a gag reflex.

Oral candidiasis (*thrush*) is common in infants. The white plaques are difficult to wipe away and have an erythematous raw base. They are found on the buccal mucosa, palate, and tongue. See Table 25-7, Abnormalities of the Eyes, Ears, and Mouth, p. 1069.

Cysts may be noted on the tongue or mouth. Thyroglossal duct cysts may open at the posterior tongue, or more commonly in the neck.

Teeth. While there is a predictable *pattern of tooth eruption*, there is wide variation in the age at which teeth appear. A rule of thumb is that a child will have 1 tooth for each month of age between 6 and 26 months, up to a maximum of 20 primary teeth.

Natal teeth are teeth that are present at birth. They are usually simply early eruptions of normal teeth, but they can be part of syndromes.

The pharynx of the infant is best seen while the baby is crying. Do not stick a tongue depressor more than two-thirds of the way over the tongue to avoid a strong gag reflex. Infants do not have prominent lymphoid tissue so you will probably not visualize the tonsils which increase in size as children grow.

Listen to the quality of the *infant's cry*. Normal infants have a vigorous cry.

New-onset stridor that appears following birth can be due to infections such as croup, a foreign body, or gastroesophageal reflux.

Inspiratory stridor beginning at birth suggests a congenital abnormality. See Table 25-8, Abnormal Infant Cries, p. 1070.

Neck.

Palpate the *lymph nodes of the neck* and assess for any additional masses such as *congenital cysts* (Fig. 25-27). Because the necks of infants are short,

it is best to palpate the neck while infants are lying supine, whereas older children are best examined while sitting. Check the position of the thyroid cartilage and trachea.

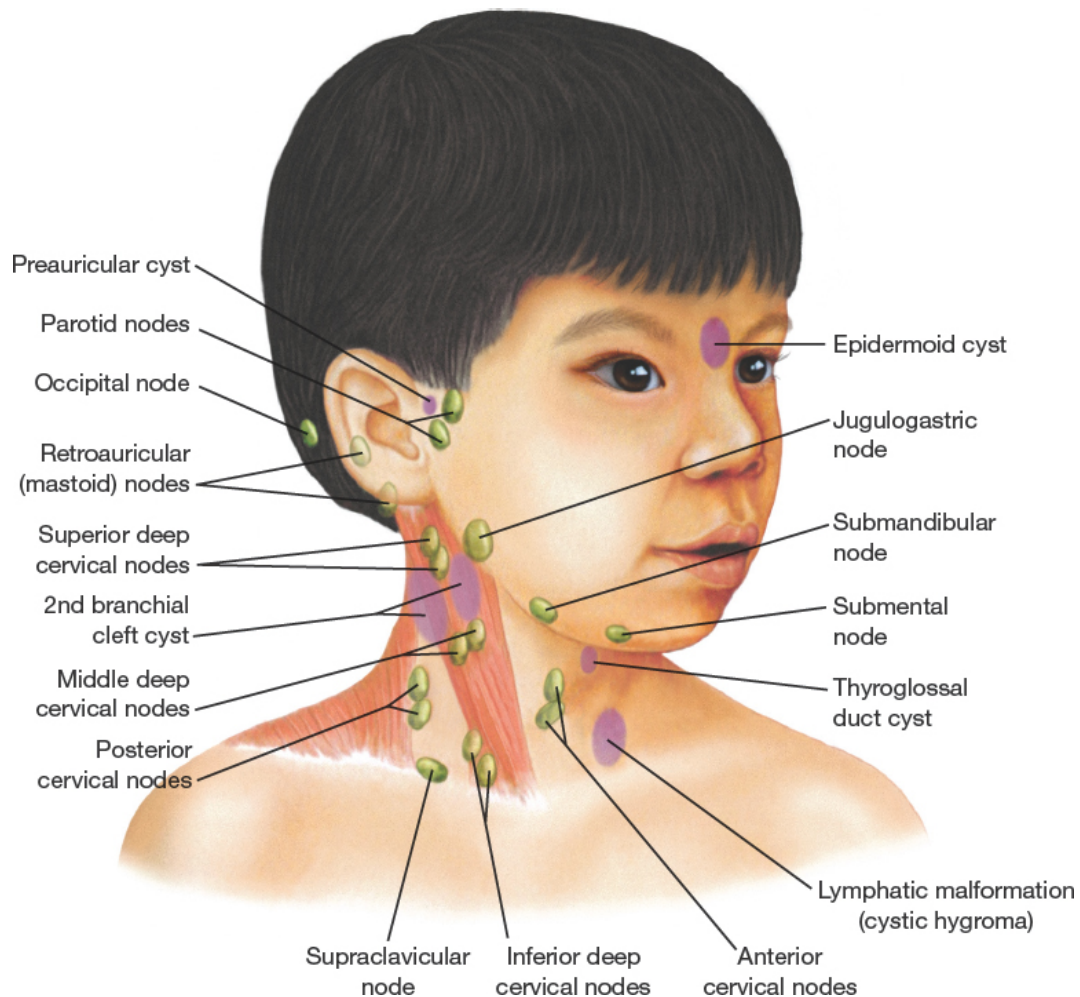

FIGURE 25-27. Nodes and cysts of the head and neck.

Branchial cleft cysts appear as small dimples or openings anterior to the midportion of the sternocleidomastoid muscle. They may be associated with a sinus tract.

Preauricular cysts and sinuses are common, pinhole-size pits, usually located anterior to the helix of the ear. They are often bilateral and may be associated with hearing deficits and renal disorders.

Thyroglossal duct cysts are located at the midline of the neck, just above the thyroid cartilage. These small, firm, mobile masses move upward with tongue protrusion or with swallowing. They are usually detected after 2 years.

Congenital torticollis, or a “wry neck,” is from bleeding into the sternocleidomastoid muscle during the stretching process during delivery or to in utero positioning. A firm fibrous mass is felt within the muscle 2 to 3 weeks after birth and generally disappears over months.

In newborns, palpate the *clavicles* and look for evidence of a fracture. If present, you may feel a break in the contour of the bone, tenderness, crepitus at the fracture site, and may notice limited movement of the arm on the affected side.

A fracture of the clavicle may occur during birth, particularly during delivery of a difficult arm or shoulder extraction.

Thorax and Lungs.

The infant’s *thorax* is more rounded than that of adults. The thin chest wall has little musculature; thus, lung and heart sounds are transmitted quite clearly. The bony and cartilaginous rib cage is soft and pliant. The tip of the xiphoid process often protrudes anteriorly, immediately beneath the skin.

Two types of chest wall abnormalities noted in childhood include *pectus excavatum* and *pectus carinatum*.

Inspection. Carefully *assess respirations and breathing patterns*. Newborns, especially those born prematurely, show periods of normal rate (30 to 40 per minute) alternating respirations that may even cease for 5 to 10 seconds. This alternating pattern of rapid and slow breathing is called “periodic respiration” or “periodic breathing.” Periodic breathing is one reason why it is optimal to measure respiratory rate over 60 seconds.

Apnea is cessation of breathing for more than 20 seconds. It is often accompanied by bradycardia and may indicate respiratory disease, central nervous system disease, or, rarely, a cardiopulmonary condition.

Do not rush to the stethoscope. Instead, observe the infant carefully as demonstrated in [Figure 25-28](#), which demonstrates locations for retractions among infants. Inspection is easiest when infants are not crying; thus, work with the parents to settle the child.

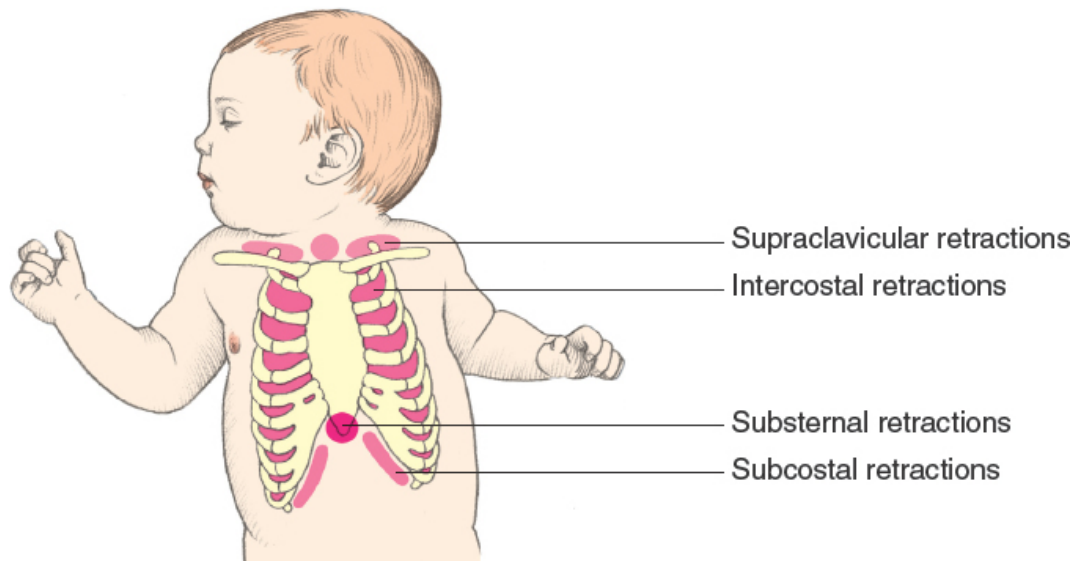

FIGURE 25-28. Anatomic locations of retractions (chest indrawing).

Observe for 30 to 60 seconds, note general appearance, respiratory rate, color, nasal component of breathing, audible breath sounds, and work of breathing ([Box 25-17](#)). Because infants are obligate nasal breathers, observe their nose as they breathe. Look for *nasal flaring*. Observe breathing with the infant's mouth closed or during nursing or sucking on a bottle to assess for nasal patency. Listen to the sounds of breathing; note any *grunting*, *audible wheezing*, or *lack of breath sounds (obstruction)*.

Nasal flaring, grunting, retractions, and wheezing are all signs of respiratory distress.

In newborns and young infants, nasal flaring may be the result of upper respiratory infections, with subsequent obstruction of their small nares, but it may also be caused by *pneumonia* or other serious respiratory infections.

Observe three aspects of the infant's breathing: *respiratory rate (i.e., tachypnea)*, *audible breath sounds* and *work of breathing*. These are

particularly relevant in assessing both upper and lower respiratory illness. Any of the abnormalities listed in [Box 25-17](#) should raise concern about underlying respiratory pathology.

A combination of respiratory signs such as nasal flaring plus grunting and tachypnea may indicate lower respiratory infections, defined as infections below the vocal cords. Examples include bronchiolitis and pneumonia.

Box 25-17. Observing Respiration

Type of Assessment	Specific Observable Pathology
General appearance	Inability to feed or smile Lack of consolability
Respiratory rate	Tachypnea (see p. 1008), apnea
Color	Pallor or cyanosis
Nasal component of breathing	Nasal flaring (enlargement of both nasal openings during inspiration)
Audible breath sounds	Grunting (repetitive, short expiratory sound) Wheezing (musical expiratory sound) Stridor (high-pitched, inspiratory noise) Obstruction (lack of breath sounds)
Work of breathing	Nasal flaring (excessive movement of nares) Grunting (expiratory noises) Retractions (chest indrawing): Supraclavicular (soft tissue above clavicles) Intercostal (indrawing of skin between ribs) Substernal (at xiphoid process) Subcostal (just below the costal margin)

Acute stridor is a potentially serious condition; causes include laryngotracheobronchitis (croup), epiglottitis, bacterial tracheitis, foreign body, hemangioma, or a vascular ring.

In infants, increased work of breathing plus abnormal findings on auscultation are the best findings for *ruling in* pneumonia. The best sign for *ruling out* pneumonia is the absence of tachypnea.

In healthy infants, the ribs do not move much during quiet breathing. Any outward movement is produced by descent of the diaphragm which compresses the abdominal contents and in turn shifts the lower ribs outward.

Asymmetric chest movement may indicate a space-occupying lesion.

Chest indrawing is inward movement of the skin between the ribs during inspiration. Movement of the diaphragm primarily affects breathing with little assistance from the thoracic muscles. As mentioned in the preceding table, four types of retractions can be noted in infants: suprasternal, intercostal, substernal, and subcostal.

Pulmonary disease in young children causes increased abdominal breathing and can result in retractions.

Head bobbing may also be seen in infants with severe respiratory distress.

Thoracoabdominal paradox, or *paradoxical breathing*, is inward movement of the chest and outward movement of the abdomen during inspiration (abdominal breathing). This is a *normal finding in newborns (but not older infants)*. It persists during active, or rapid eye movement (REM), sleep even when it is no longer seen during wakefulness or quiet sleep because of the decreased muscle tone of active sleep. As muscle strength increases and chest wall compliance decreases with age, abdominal breathing should no longer be noted. If observed, it may signify respiratory disease.

Airway obstruction or lower respiratory tract disease in infants can result in the *Hoover sign*, or paradoxical (seesaw) breathing in which the abdomen moves outward while the chest moves inward during inspiration.

Children with *muscle weakness* may be noted to have paradoxical breathing at several years of age.

Palpation. Although it is challenging in infants, you can try to assess tactile fremitus by *palpation*. Place your hand on the chest when the infant cries or makes noise. Place your hand or fingertips over each side of the chest and feel for symmetry in the transmitted vibrations. Percussion is not helpful in

infants except in extreme instances. The infant's chest is hyperresonant throughout, and it is difficult to detect abnormalities on palpation or percussion.

Because of the excellent transmission of sounds throughout the chest, any abnormalities of tactile fremitus or on percussion suggest severe pathology, such as a large pneumonic consolidation.

Auscultation. Infant breath sounds are louder and harsher than those of adults because the stethoscope is closer to the origin of the sounds. It is often difficult to distinguish transmitted upper airway sounds from sounds originating in the chest (Box 25-18). Upper airway sounds tend to be loud, transmitted symmetrically throughout the chest, and loudest as you move your stethoscope toward the neck. They are usually coarse inspiratory sounds. Lower airway sounds are loudest over the site of pathology, are often asymmetric, and often occur during expiration. You can also hold your stethoscope just above the infant's mouth and nose to differentiate upper airway from lower airway sounds.

Biphasic sounds imply severe obstruction from intrathoracic airway narrowing or severe obstruction from extrathoracic airway narrowing.

Box 25-18. Distinguishing Upper Airway from Lower Airway Sounds in Infants

Technique	Upper Airway	Lower Airway
Compare sounds from nose/stethoscope	Same sounds	Often different sounds
Listen to harshness of sounds	Harsh and loud	Variable
Note symmetry (left/right)	Symmetric	Often asymmetric
Compare sounds at different locations (higher or lower)	Sounds are louder as stethoscope is moved up chest	Often sounds are louder lower in chest toward abdomen
Inspiratory vs. expiratory	Almost always inspiratory	Often has expiratory phase

Hold stethoscope above infant's mouth	Inspiratory sounds remain loud	Often quieter than by auscultation of the chest
---------------------------------------	--------------------------------	---

Diminished breath sounds in one side of the chest of a newborn suggest unilateral lesions (e.g., congenital diaphragmatic hernia or pneumothorax).

Expiratory sounds usually arise from an intrathoracic source, whereas inspiratory sounds can arise from an extrathoracic airway such as the trachea or from an intrathoracic source. During expiration, the diameter of the intrathoracic airways decreases because radial forces from the surrounding lung do not “tether” the airways open as occurs during inspiration. Higher flow rates during inspiration produce turbulent flow, resulting in appreciable sounds.

Upper respiratory infections are not serious in infants but can produce loud inspiratory sounds that are often transmitted to the chest.

The characteristics of the *breath sounds*, such as vesicular and bronchovesicular, and of the *adventitious* lung sounds, such as crackles, wheezes, and rhonchi, are the same as those for adults, except that they may be more difficult to distinguish in infants and often occur together.

Wheezes and rhonchi are common in infants. *Wheezes*, often audible without the stethoscope, occur more frequently than in adults because of the smaller size of the tracheobronchial tree. *Rhonchi* reflect obstruction of larger airways, or bronchi. *Crackles* (rales) are discontinuous sounds (see p. 483), near the end of inspiration; they are usually caused by lung disorders and are far less likely to represent cardiac failure in infants than in adults. They tend to be harsher than in adults.

Wheezes in infants occur commonly from asthma and less commonly from bronchiolitis.

Rhonchi in infants occur with upper respiratory infections.

Crackles can be heard with pneumonia and bronchiolitis.

Heart

Inspection. Before examining the heart, observe the infant carefully for any cyanosis. Check particularly for *central cyanosis* which is involvement of the lips, tongue and sublingual tissues in addition to the hands and feet (Box 25-19). The best area to look for central cyanosis is the tongue and oral mucosa, not the nail beds, lips, or the extremities. *Acrocyanosis* in the newborn, which spares the oral mucosa, is discussed on pages 957 and 959.

Central cyanosis is always abnormal because many congenital cardiac abnormalities, as well as respiratory diseases, present with cyanosis.³⁶ See Table 25-10, Cyanosis in Children, p. 1072, and Table 25-11, Congenital Heart Murmurs, pp. 1073–1075.

Box 25-19. Cardiac Causes of Central Cyanosis in Infants and Children

Age of Onset	Potential Cardiac Cause
Immediately at birth or within a few days	Transposition of the great arteries Pulmonary valve atresia Severe pulmonary valve stenosis Possibly Ebstein malformation Additional conditions (often within days): Total anomalous pulmonary venous return Hypoplastic left heart syndrome Truncus arteriosus (sometimes) Single ventricle variants
Weeks, months, or years of life	All of the above plus: Pulmonary vascular disease with atrial, ventricular, or great vessel shunting (right-to-left shunting)

A true strawberry pink is normal, whereas any hint of raspberry red suggests desaturation and requires urgent evaluation. The distribution of cyanosis should be evaluated. An oximetry reading will confirm desaturation.

In general, cardiac causes of central cyanosis involve right-to-left shunting and can be caused by a variety of congenital cardiac lesions.

Observe the infant for *general signs of health*. The infant’s nutritional status, responsiveness, irritability, and fatigue are all clues that may be useful in

evaluating cardiac disease. Note that noncardiac findings are often present in infants with cardiac disease (Box 25-20).

The combination of tachypnea, tachycardia, and hepatomegaly in infants suggests *heart failure*.

Box 25-20. Noncardiac Findings Commonly Present in Infants with Cardiac Disease

Poor feeding	Tachypnea	Poor overall appearance
Failure to thrive	Hepatomegaly	Weakness
Irritability	Clubbing	Fatigue

Observe the respiratory rate and pattern to help distinguish the degree of illness and cardiac versus pulmonary diseases. An increase in respiratory effort is expected from pulmonary diseases, whereas in cardiac disease there may be tachypnea without increased work of breathing (called “peaceful tachypnea”) until heart failure becomes significant.

Palpation. Palpation of the chest wall will allow you to assess volume changes within the heart. For example, a hyperdynamic precordium reflects a big volume change.

The *point of maximal cardiac impulse*, or *PMI*, is not always palpable in infants and is affected by respiratory patterns, a full stomach, and the infant’s positioning. It is usually an interspace higher than in adults during the first few years of life because the heart lies more horizontally within the chest.

A “rolling” heave at the left sternal border suggests an increase in right ventricular work, whereas the same kind of motion closer to the apex suggests the same thing for the left ventricle.

Thrills are palpable when turbulence within the heart or great vessels is transmitted to the surface. Knowledge of the structures of the precordium helps pinpoint the origin of the thrill. Thrills are easiest to feel with your palm or the base of your fingers rather than your fingertips. Thrills have a somewhat rough, vibrating quality. Figure 25-29 shows locations of thrills that occur in infants and children from various cardiac abnormalities.

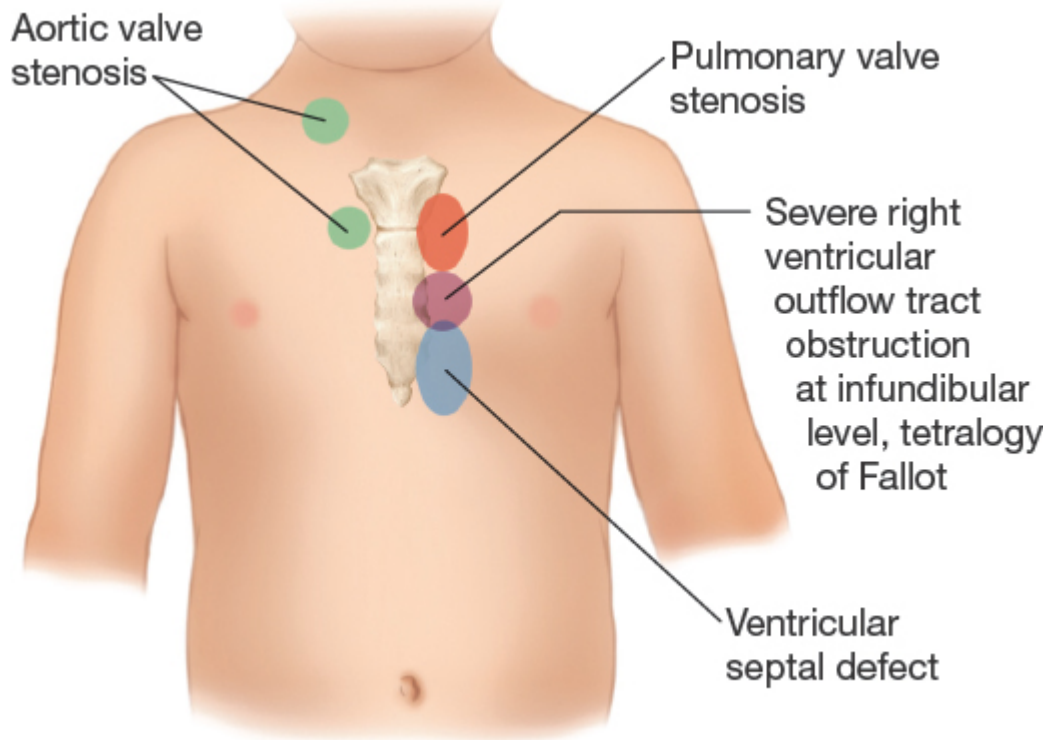

FIGURE 25-29. Location of thrills in infants and children.

A patent ductus arteriosus (*PDA*) is associated with hyperdynamic precordium and bounding distal pulses.

Visible and palpable chest pulsations suggest a hyperdynamic state from either increased metabolic rate or inefficient pumping as a result of an underlying *cardiac defect*.

Auscultation. You can evaluate the *heart rhythm* more easily in infants by listening to the heart than by feeling the peripheral pulses; in older children assess the rhythm either way (see [Box 25-18](#)).

The most common abnormal dysrhythmia in infants is supraventricular tachycardia (SVT). It can occur at any age and is sometimes found on examination. The child may look healthy, pale, or moderately ill. The heart rate is sustained and regular at around 220 beats per minute or more. SVT in older children is more likely to be truly paroxysmal, with episodes of varying duration and frequency.

Infants and children commonly have a normal sinus dysrhythmia, with the heart rate increasing on inspiration and decreasing on expiration, sometimes quite abruptly. This normal finding can be identified by its repetitive nature and its correlation with respiration (Box 25-21).

Box 25-21. Characteristics of Normal Variants of Heart Rhythms in Children

Characteristics	Atrial Premature Contractions (APCs) or Ventricular Premature Contractions (VPCs)	Normal Sinus Dysrhythmias
Most common age	Neonates (may occur at any time)	After infancy Throughout childhood
Correlation with respiration	No	Yes: Increases on inspiration, decreases on expiration
Effect of exercise on tachycardia	Eradicated by exercise May be more frequent post-exercise	Disappears
Characteristic of rhythm	Skipped or missed beat Irregularly occurring	Gradually faster with inspiration Often suddenly slower on expiration
Number of beats	Usually single abnormal beats	Several beats, usually in repetitive cycles
Severity	Usually benign	Benign (by definition)

Although ventricular premature contractions generally occur in otherwise healthy infants, they can occur with underlying cardiac disease, particularly cardiomyopathies and congenital heart disorders. Electrolyte or metabolic disturbances are also possible causes.

Many neonates and some older children have premature atrial or ventricular beats that are often described as “skipped” beats. You can usually eradicate them by increasing their intrinsic sinus rate through exercise such as crying in an infant or jumping in an older child, although they may also be more frequent in the postexercise period. In a completely healthy child, they are usually benign and rarely persist.

Distant heart tones suggest *pericardial effusion*.

Heart Sounds. Heart sounds are very challenging to assess in infants because they are rapid and often obscured by respiratory or other sounds. Nevertheless, attempt to evaluate the S_1 and S_2 heart sounds carefully and systematically. They are normally crisp. You can usually hear the second sounds (S_2) at the base separately, but they should fuse into a single sound in deep expiration.

Pathologic arrhythmias in children can be from *structural cardiac lesions* but also from other causes such as drug ingestion, metabolic abnormalities, endocrine disorders, serious infections, and postinfectious states, or conduction disturbances without structural heart disease.

Try to detect a split S_2 by examining the infant when the infant is completely quiet or asleep. This split is usually reassuring although there are exceptions as noted below.

In addition to trying to detect splitting of the S_2 , listen for the intensity of A_2 and P_2 . The aortic, or first component of the second sound at the base, is normally louder than the pulmonic, or second component (Fig. 25-30).

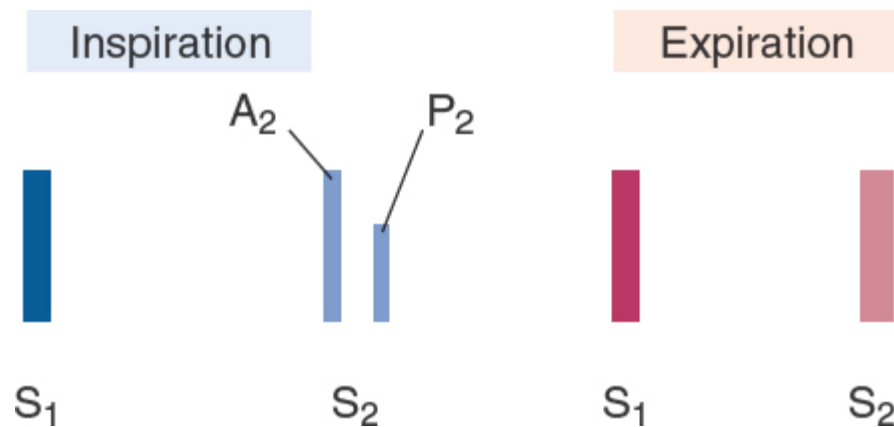

FIGURE 25-30. Healthy heart sounds in infants.

A louder-than-normal pulmonic component, particularly when louder than the aortic sound, suggests pulmonary hypertension

or an atrial septal defect (ASD).

Persistent splitting of S_2 may indicate a right ventricular volume load such as atrial septal defect, or cardiac lesions associated with pulmonary hypertension.

You may detect *third heart sounds* which are low-pitched, early diastolic sounds best heard at the lower left sternal border, or apex; they reflect rapid ventricular filling. These are frequently heard in children and are normal. A fourth heart sound (S_4), not often heard in children, is a low-frequency, late diastolic sound, occurring just before the first heart sound.

A high-intensity third heart sound, or a gallop, is a sign of underlying pathology.

A *fourth heart sound* represents decreased ventricular compliance, suggesting heart failure.

You may also detect an *apparent gallop* (widely split S_2 that varies), in the presence of a normal heart rate and rhythm. This is frequently found in normal children and does not represent pathology.

A true *gallop rhythm* (in contrast to a widely split S_2 which gives an apparent gallop)—tachycardia plus a loud S_3 , S_4 , or both—is pathologic and indicates *heart failure (poor ventricular function)*.

Heart Murmurs. One of the most challenging aspects of the cardiac examination in children is the evaluation of *heart murmurs*. In addition to listening to a squirming, perhaps uncooperative child, a major challenge is distinguishing common benign murmurs from unusual or pathologic ones.

Characterize heart murmurs in infants and children by noting their specific location (e.g., left upper sternal border, not just left sternal border), timing, intensity, and quality. If each murmur is delineated completely, the diagnosis is usually made clinically; laboratory tools such as ECG, chest x-ray, and echocardiography may be needed for confirmation and better characterization.

Many (but not all) children with serious cardiac malformations have signs and symptoms other than a heart murmur obtainable on careful history or examination. Many have noncardiac signs and symptoms, including evidence of genetic defects that may offer helpful diagnostic clues.

Any of the noncardiac findings that frequently accompany cardiac disease in children markedly raises the possibility that a murmur is pathologic.

Most children, if not all, will have one or more *functional*, or *benign*, heart murmurs before reaching adulthood.^{37–39} It is important to identify functional murmurs by their specific qualities rather than by their intensity. You will learn to recognize the common functional murmurs of infancy and childhood, which under most circumstances do not require evaluation. An important rule of thumb is that, by definition, *benign murmurs in children have no associated abnormal findings* and are growing normally.

Some *pathologic murmurs of congenital heart disease* are present at birth. Others are not apparent until later, depending on their severity, drop in pulmonary vascular resistance following birth, or changes associated with growth of the child. Table 25-11, Congenital Heart Murmurs, on pp. 1073–1075, shows examples of pathologic murmurs of childhood.

Box 25-22 characterizes two *benign* heart murmurs in infants according to their locations and key characteristics.

Box 25-22. Two Common Benign Murmurs in Infants



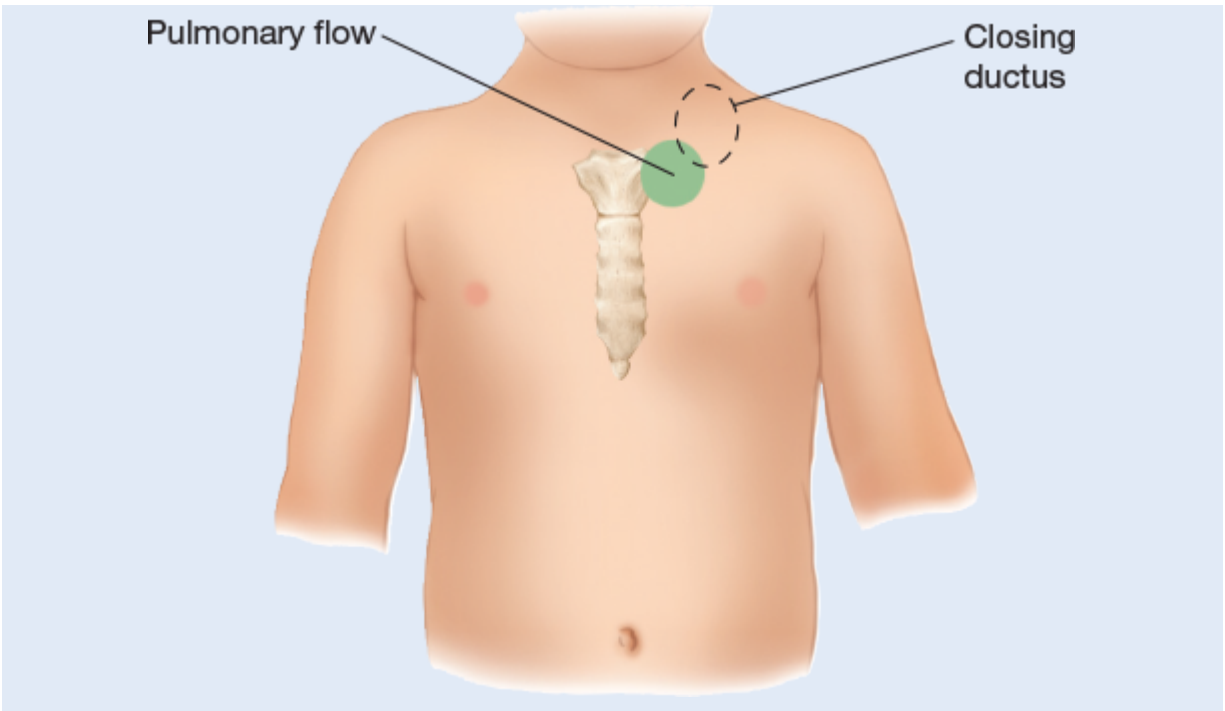

Typical Age	Name	Characteristics	Description and Location
Newborn	<i>Closing ductus</i>		Harsh, ejectile (crescendo) systolic murmur, as PDA closes becomes continuous Upper left sternal border
Newborn to 1 yr	<i>Peripheral pulmonary flow murmur</i>		Soft, ejectile, systolic Upper left sternal border, radiating to lung fields and axillae

In some infants, you will detect a soft, ejectile murmur heard in the axilla and back. This represents benign peripheral pulmonary stenosis, which is partly the result of inadequate pulmonary artery growth in utero (when there is little pulmonary blood flow) and the sharp angle at which the pulmonary artery curves backward. In the absence of any physical findings to suggest additional underlying diseases, this *peripheral pulmonary stenosis murmur* (which is common) can be considered benign and usually disappears by 1 year.

A pulmonary flow murmur in the newborn with other signs of disease is more likely to be pathologic. Diseases may include Williams syndrome, congenital rubella syndrome, and Alagille syndrome. These conditions have pulmonary artery stenosis and differ from the benign peripheral pulmonary stenosis.

When you detect a murmur in a child, note all of the qualities as described in [Chapter 16](#), Cardiovascular System, to help you distinguish *pathologic murmurs* from benign murmurs. Heart murmurs that reflect underlying structural heart disease are easier to evaluate if you have a good knowledge of intrathoracic anatomy and the functional cardiac changes following birth and if you understand the physiologic basis for heart murmurs. Understanding these physiologic changes can help you distinguish pathologic murmurs from benign heart murmurs in children ([Box 25-23](#)).

A newborn with a heart murmur and central cyanosis is likely to have congenital heart disease and requires urgent cardiac evaluation.

Box 25-23. Physiologic Basis for Selected Pathologic Heart Murmurs

Change in Pulmonary Vascular Resistance

- Heart murmurs that are dependent on a postnatal drop in pulmonary vascular resistance, allowing turbulent flow from the high-pressure systemic circuit to the lower-pressure pulmonary circuit, are not audible until such a drop has occurred. Except in premature infants, murmurs of a ventricular septal defect or PDA are sometimes not heard in the first few days of life and usually become audible after a week to 10 days.

Obstructive Lesions

- Obstructive lesions, such as pulmonic and aortic stenosis, are caused by normal blood flow through two small valves. They are not dependent on a drop in pulmonary vascular resistance. They are audible at birth.

Pressure Gradient Differences

- Murmurs of atrioventricular valve regurgitation are audible at birth because of the high-pressure gradient between the ventricle and its atrium.

Changes Associated with Growth of Children

- Some murmurs do not follow the patterns above but become audible because of alterations in normal blood flow that occur with growth. For example, even though it is an obstructive defect, aortic stenosis may not be audible until considerable growth has occurred and is frequently not heard until adulthood, although a congenitally abnormal valve is responsible. Similarly, the pulmonary flow murmur of an atrial septal defect may not be heard for a year or more because right ventricular compliance gradually increases and the shunt becomes larger, eventually producing a murmur caused by too much blood flow across a normal pulmonic valve.

Characteristics of specific pathologic heart murmurs in children are described in Table 25-11, Congenital Heart Murmurs, pp. 1073–1075.

Peripheral Vascular System. The major branches of the aorta can be assessed by evaluation of the *peripheral pulses*. All neonates should have an evaluation of all pulses at the time of their newborn examination. In neonates and infants, the *brachial artery pulse in the antecubital fossa is easier to feel than the radial artery pulse at the wrist*. Both temporal arteries should be felt just in front of the ear.

The absence or diminution of femoral pulses is indicative of *coarctation of the aorta*. If you cannot detect femoral pulses, measure blood pressures of one of the lower and both upper extremities. Normally, the blood pressure in the lower extremity is slightly higher than in the upper extremities. If they are equal or lower in the leg, coarctation is likely to be present.

Palpate the femoral pulses. They lie in the midline just below the inguinal crease, between the iliac crest and the symphysis pubis. Take your time to search for femoral pulses; they are difficult to detect in chubby, squirming infants. Use the pads of your index and middle finger together to maximize your chance of finding the pulse. If you first flex the infant's thighs on the abdomen, this may overcome the reflex flexion that occurs when you then extend the legs.

Palpate the pulses in the lower extremities using your index or middle finger. The dorsalis pedis and posterior tibial pulses (Fig. 25-31) may be difficult to feel unless there is an abnormality involving aortic run-off. Normal pulses should have a sharp rise and should be firm and well localized.



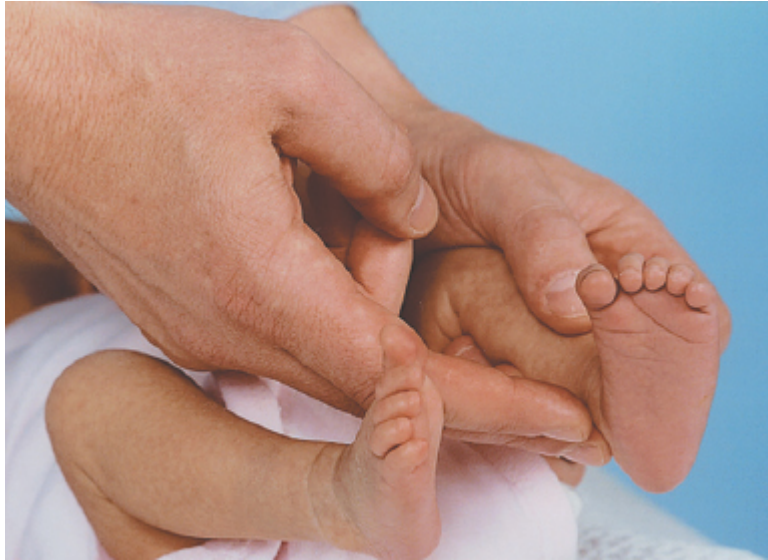

FIGURE 25-31. Palpating pulses in the lower extremity.

A weak or thready, difficult-to-feel pulse may reflect myocardial dysfunction and heart failure, particularly if associated with an unusual degree of tachycardia.

Although the pulses in the feet of neonates and infants are often faint, several conditions can cause full pulses, such as a patent ductus arteriosus or truncus arteriosus.

As discussed on p. 954, carefully measure the *blood pressure* of infants and children (using an appropriate-sized infant blood pressure cuff) as part of the cardiac examination.

Breasts.

The breasts of the newborn in both males and females are often enlarged from maternal estrogen effect; this may last several months. The breasts may also be engorged with a white liquid, sometimes colloquially called “witch’s milk,” which may last 1 or 2 weeks.

In premature thelarche, breast development occurs, most often between 6 months and 2 years. Other signs of puberty or hormonal abnormalities are not present.

Abdomen

Inspection. Inspect the abdomen with the infant lying supine (and, optimally, asleep). The infant's abdomen is protuberant as a result of poorly developed abdominal musculature. You will easily notice abdominal wall blood vessels and intestinal peristalsis.

Inspect the newborn's *umbilical cord* to detect abnormalities. Normally, there are two thick-walled umbilical arteries and one larger but thin-walled umbilical vein which is usually located at the 12 o'clock position.

A single umbilical artery may be associated with congenital anomalies or be an isolated anomaly.

The umbilicus in the newborn may have a long cutaneous portion (*umbilicus cutis*) which is covered with skin, and an amniotic portion (*umbilicus amnioticus*) which is covered by a firm gelatinous substance. The amniotic portion dries up and falls off within 2 weeks, whereas the cutaneous portion retracts to be flush with the abdominal wall.

An umbilical granuloma at the base of the navel is the development of pink granulation tissue formed during the healing process.

Inspect the area around the umbilicus for redness or swelling. The normal healing process of the umbilical stump produces a sometimes foul-smelling, moist exterior at the point of healing. However, the abdominal skin around the umbilicus should be the same color as the baby's abdomen.

Infection of the umbilical stump (*omphalitis*) is characterized by periumbilical edema and erythema.

Umbilical hernias are detectable by a few weeks of age. Most disappear by 1 year, nearly all by 5 years. Umbilical hernias in infants are caused by a defect in the abdominal wall and can be quite protuberant with increased intra-abdominal pressure (e.g., during crying).

In some infants, you will notice a *diastasis recti*. This involves separation of the two rectus abdominis muscles, causing a midline ridge most apparent when the infant contracts the abdominal muscles. A benign condition in most cases, it resolves during early childhood.

Auscultation. Auscultation of a quiet infant's abdomen is easy. You may hear an orchestra of musical tinkling bowel sounds upon placement of your stethoscope on the infant's abdomen.

An increase in pitch or frequency of bowel sounds is heard with gastroenteritis. Intestinal obstruction often produces a silent abdomen.

Percussion and Palpation. You can percuss an infant's abdomen as you would an adult's but you may note greater tympanic sounds because of the infant's propensity to swallow air. Percussion is useful for determining the size of organs and abdominal masses.

A silent, tympanic, distended, and tender abdomen suggests peritonitis.

It is easy to palpate an infant's abdomen because infants like being touched. A useful technique to relax the infant is to hold the legs flexed at the knees and hips with one hand and palpate the abdomen with the other.

A pacifier may quiet the infant in this position.

When palpating the liver, start gently low in the abdomen, moving upward with your fingers. This technique helps to identify an extremely enlarged liver that extends down into the pelvis. With a careful examination, you can feel the liver edge in most infants, 1 to 3 cm below the right costal margin.

Among newborns, causes of hepatomegaly include hepatitis, storage diseases, vascular congestion, and late presentation of biliary obstruction.

One technique for assessing liver size in infants is simultaneous percussion and auscultation.⁴⁰ Percuss and simultaneously auscultate, noting a change in sound as you percuss over the liver or beyond it (Box 25-24).

Box 25-24. Liver Size in Healthy Term Newborns

By palpation and percussion⁴¹
Projection below right costal margin

Mean, 5.9 ± 0.7 cm
Mean, 2.5 ± 1.0 cm

The *spleen*, like the liver, is felt easily in most infants. It is soft with a sharp edge and it projects downward like a tongue from under the left costal margin. The spleen is moveable and rarely extends more than 1 to 2 cm below the left costal margin.

Splenomegaly can be due to infections, hemolytic anemias, infiltrative disorders, inflammatory or autoimmune diseases, and portal hypertension.

Palpate the *other abdominal structures*. You will commonly note pulsations in the epigastrium caused by the aorta. This is felt on deep palpation to the left of the midline. Rarely, you may be able to palpate the kidneys of infants by carefully placing the fingers of one hand in front of and those of the other behind each kidney. The descending colon is a sausage-like mass in the left lower quadrant.

Abnormal abdominal masses in infants can be associated with the kidney (e.g., hydronephrosis), bladder (e.g., urethral obstruction), bowel (e.g., stool from Hirschsprung disease, or intussusception), and tumors.

Once you have identified the normal structures in the infant's abdomen, use palpation to identify abnormal masses.

In pyloric stenosis, deep palpation in the right upper quadrant or midline can reveal an "olive," or a 2-cm firm pyloric mass. While the infant is feeding you might see peristaltic waves pass across the abdomen. Infants present at about 4 to 6 weeks of age.

Male Genitalia.

Inspect the male genitalia with the infant supine noting the appearance of the penis, testes, and scrotum.

The *foreskin* (*prepuce*) completely covers the *glans penis*. It is nonretractable at birth though you may be able to retract it enough to visualize the external urethral meatus.

The foreskin gradually loosens over months to years and becomes retractable. The rate of circumcision had declined over several decades in

North America and varies worldwide, depending on cultural practices. While the AAP, CDC, and other experts state that the health benefits of newborn male circumcision (reduced risks of HIV and other sexually transmitted infections) outweigh the risks, the AAP states that the benefits are not great enough to recommend universal newborn circumcision and therefore recommends that the final decision should still be deferred to parents based on their religious, ethical, and cultural beliefs.⁴²

Hypospadias refers to an abnormal location of the urethral orifice to some point along the ventral surface of the glans or shaft of the penis (see Table 25-13, Male Genitourinary System, p. 1077). The foreskin is incompletely formed ventrally.

Inspect the *shaft of the penis*, noting any abnormalities on the ventral surface. Make sure the penis appears straight.

A fixed, downward bowing of the penis is a *chordee*; this may accompany a hypospadias. *Micropenis* is a normally structured penis with length <1.9 cm.

Inspect the *scrotum* noting rugae, which should be present by 40 weeks' gestation. Scrotal edema may be present for several days following birth because of the effect of maternal estrogen.

Palpate the testes in the scrotal sacs, proceeding downward from the external inguinal ring to the scrotum. If you feel a testis up in the inguinal canal, gently milk it downward into the scrotum. The newborn's testes should be about 10 mm in width and 15 mm in length and should lie in the scrotal sacs most of the time.

The incidence of undescended testes (*cryptorchidism*) is about 30% among premature infants, 3% among term neonates, and 1% by 1 year of age. In newborns with an undescended testicle, the scrotum often appears underdeveloped and tight; palpation reveals an absence of scrotal contents (see Table 25-13, Male Genitourinary System, p. 1077).

Examine the testes for swelling within the scrotal sac and over the inguinal ring. If you detect swelling in the scrotal sac try to differentiate it from the

testis. Note whether the size changes when the infant increases abdominal pressure by crying. See if your fingers can get above the mass, trapping it in the scrotal sac. Apply gentle pressure to try to reduce the size of the mass and note any tenderness. Note whether it transilluminates ([Fig. 25-32](#)).

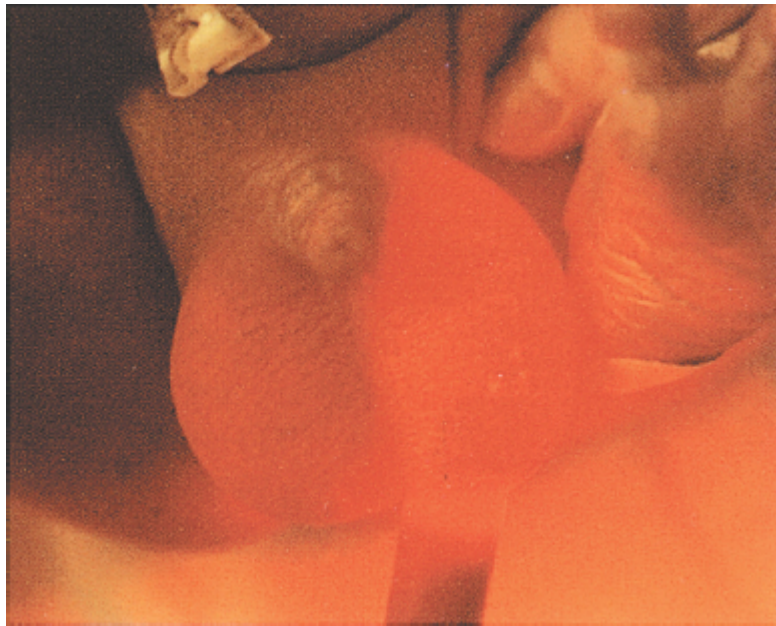

FIGURE 25-32. Transillumination of a hydrocele. (From Fletcher M. *Physical Diagnosis in Neonatology*. Lippincott-Raven; 1998.)

Two common scrotal masses in newborns are hydroceles and inguinal hernias; frequently both coexist, and both are more common on the right side. Hydroceles overlie the testes and the spermatic cord, and can be communicating (i.e., reducible) or noncommunicating (i.e., nonreducible). They can be transilluminated ([Fig. 25-32](#)). Most resolve by 18 months. Hernias are separate from the testes, are usually reducible, and often do not transilluminate. They do not resolve. Sometimes a thickened spermatic cord (called the *silk sign*) is noted.

Female Genitalia.

Become familiar with the anatomy of an infant's female genitalia. Examine the female genitalia with the infant supine.

In the newborn female, the genitalia on inspection are prominent due to the effects of maternal estrogen (this decreases during the first year).

The *labia majora* and *minora* have a dull pink color in light-skinned infants and may be hyperpigmented in dark-skinned infants. During the first few weeks of life there is often a milky white vaginal discharge that may be blood tinged and is a result of the effects of hormonal withdrawal; this is not a cause for concern.

Ambiguous genitalia, involving masculinization of the female external genitalia, is a rare condition caused by endocrine disorders such as *congenital adrenal hyperplasia*.

Examine the different structures systematically, including the size of the *clitoris*, the color and size of the *labia majora*, and any rashes, bruises, or external lesions (Fig. 25-33).

Labial adhesions occur frequently, tend to be paper thin, and often disappear without treatment. The adhesions attach the labial minora to each other at the midline.

Next, separate the *labia majora* at their midpoint with the thumb of each hand, or as shown in Figures 25-85 and 25-86 on page 1027. Inspect the *urethral orifice* and the *labia minora*. Assess the *hymen*, which in newborns and infants is a thickened, avascular structure with a central orifice, covering the vaginal opening. You should note a *vaginal opening*, although the hymen will be thickened and redundant. Note any discharge.

An imperforate hymen may be noted at birth.

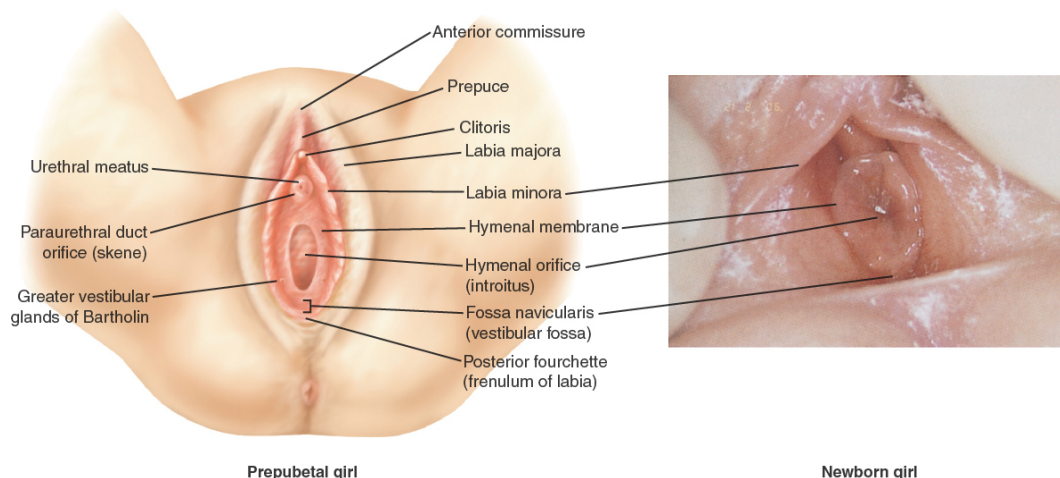

FIGURE 25-33. Highly estrogenized hymen of a newborn with thickening and hypertrophy of hymenal tissue.

Rectum and Anus.

In general, a digital rectal examination is not performed on infants or children unless there is question of patency of the anus or an abdominal mass. In such cases, flex the infant's hips and fold the legs to the head. Use your lubricated and gloved pinky to perform the examination.

A common cause of blood in the stool of infants is an *anal fissure* which is a superficial break in the surface of the anus and observable with the naked eye.

Musculoskeletal System.

Significant changes in the musculoskeletal system occur during infancy. Much of the examination of the infant focuses on detection of congenital abnormalities, particularly in the hands, spine, hips, legs, and feet.

Combine the musculoskeletal examination with the neurologic and developmental examination. It is also worthwhile to remember the mnemonic the assessment of the musculoskeletal system of IPROMS (*"I promise. . ."*) which includes inspection, palpation of bony structures and related joint and soft tissue structures, assessment of range of motion, and special maneuvers to test specific movements.

See discussion of approach to the musculoskeletal examination in Chapter 23, Musculoskeletal System, pp. 748–751.

Inspection can reveal gross deformities such as dwarfism, congenital abnormalities of extremities or digits, and amniotic bands that constrict an extremity.

The *newborn's hands* are clenched. Because of the palmar grasp reflex (see the discussion on the nervous system, p. 990), you will need to help the infant extend the fingers. Inspect the fingers carefully, noting any defects.

Skin tags, remnants of digits, *polydactyly* (extra fingers), or *syndactyly* (webbed fingers) are congenital defects noted at birth.

Palpate along the *clavicle* noting any lumps, tenderness, or crepitus; these may indicate a fracture which can occur during a difficult birth.

Inspect the *spine* carefully especially for major defects. Note any subtle abnormalities including pigmented spots, hairy patches, or deep pits.

Major defects of the spine such as meningocele are often detected by ultrasound before birth and if present within 1 cm or so of the midline, may overlie external openings of sinus tracts that extend to the spinal canal. Do not probe any sinus tracts because of the risk of infection.

Palpate the spine in the lumbosacral region, noting any deformities of the vertebrae.

Spina bifida occulta (a defect of the vertebral bodies) may be associated with defects of the spinal cord, which can cause severe neurologic dysfunction.

Examine the newborn and infant's *hips* carefully at each examination for signs of dislocation.^{43,44} All babies should receive serial hip examinations until they are walking. Two special maneuvers to detect hip instability are often performed. One tests for the presence of a posteriorly dislocated hip (*Ortolani test*), and another tests for the ability to sublux or dislocate an intact but unstable hip (*Barlow test*). The Ortolani and Barlow tests are usually performed together in either sequence.

Developmental dysplasia of the hip is important to detect as early treatment has excellent outcomes.

A soft audible “click” heard with these maneuvers does not prove a *dislocated hip* but should prompt a careful examination.

Ortolani Test. Make sure the baby is relaxed for these techniques. For the *Ortolani test*, place the baby supine with the legs pointing toward you (Fig. 25-34). Flex the legs to form right angles at the hips and knees, placing your index fingers over the greater trochanter of each femur and your thumbs over the lesser trochanters (Fig. 25-35). Abduct both hips simultaneously until the lateral aspect of each knee touches the examining table (Fig. 25-36).



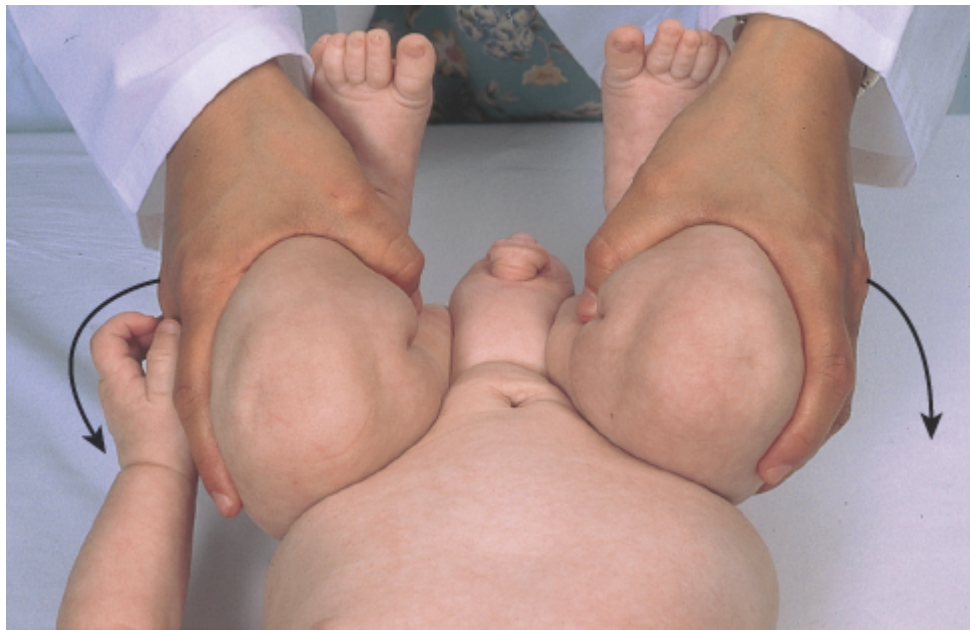

FIGURE 25-34. Ortolani test, overhead view.

With a developmental dysplasia of the hip, you feel a “clunk” as the femoral head, which lies posterior to the acetabulum, enters the acetabulum. A palpable movement of the femoral head back into place constitutes a *positive Ortolani sign*.

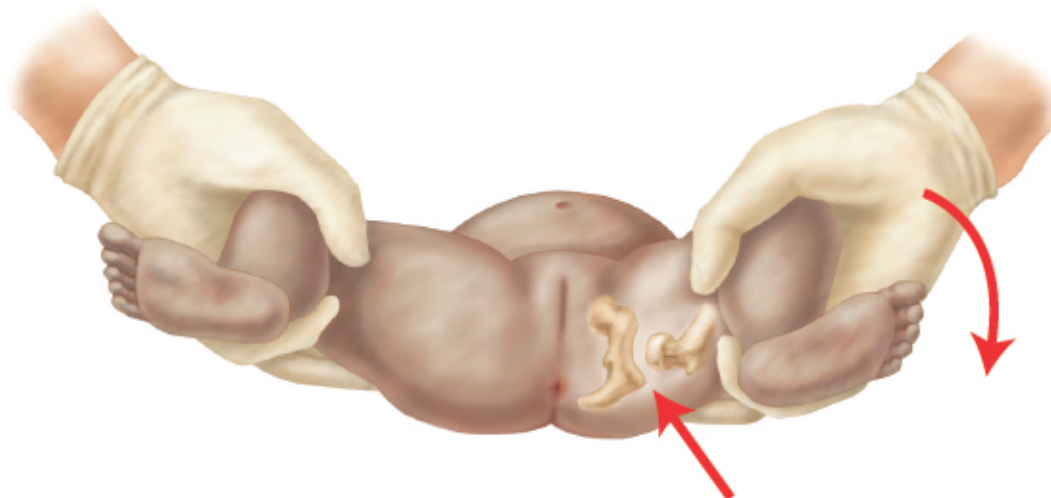

FIGURE 25-35. Ortolani test, starting position.

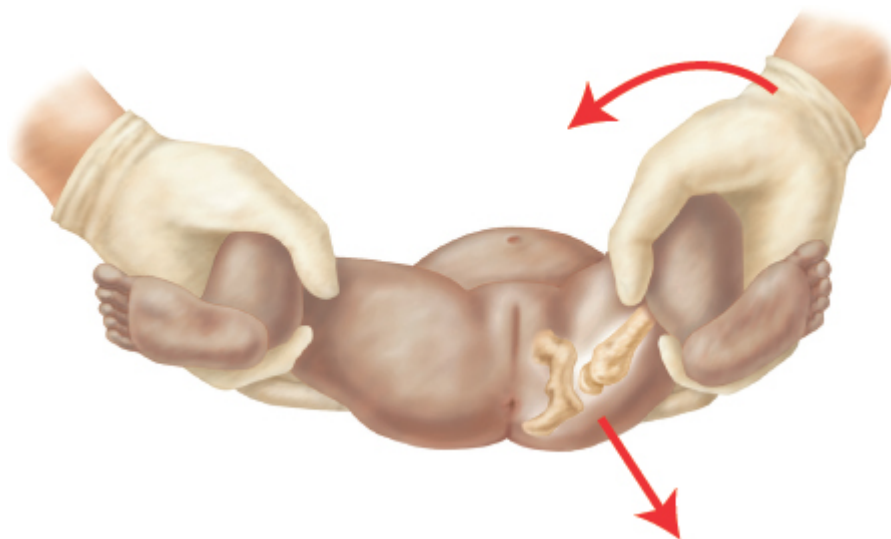

FIGURE 25-36. Ortolani test, ending position.

Barlow Test. For the *Barlow test*, place your hands in the same position as for the Ortolani test. Pull the leg forward (Fig. 25-37) and adduct with posterior force; that is, press in the opposite direction with your thumbs moving down toward the table and outward, applying pressure posteriorly (Fig. 25-38). Feel for any movement of the head of the femur laterally. Normally, there is no movement and the hips feel “stable.”

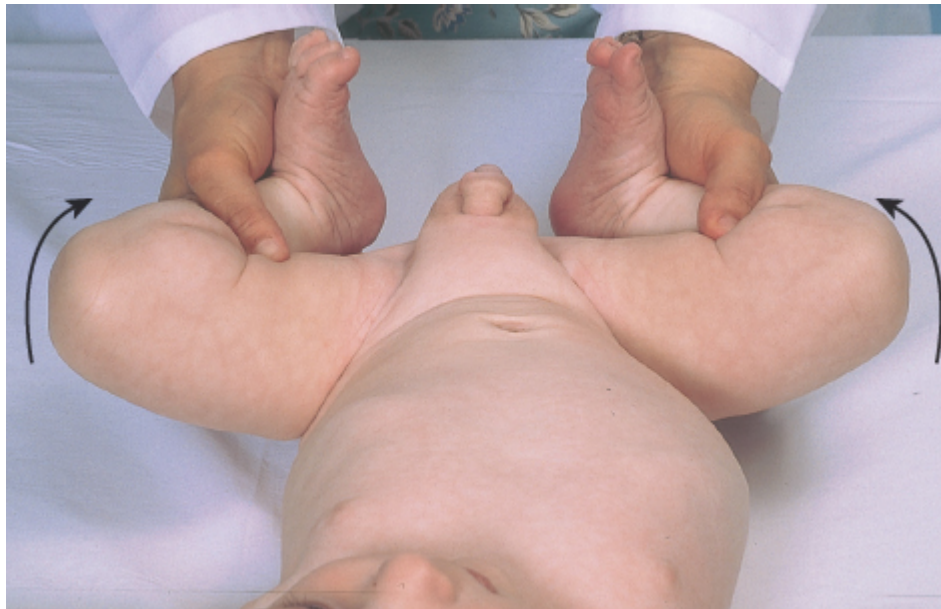

FIGURE 25-37. Barlow test, overhead view.

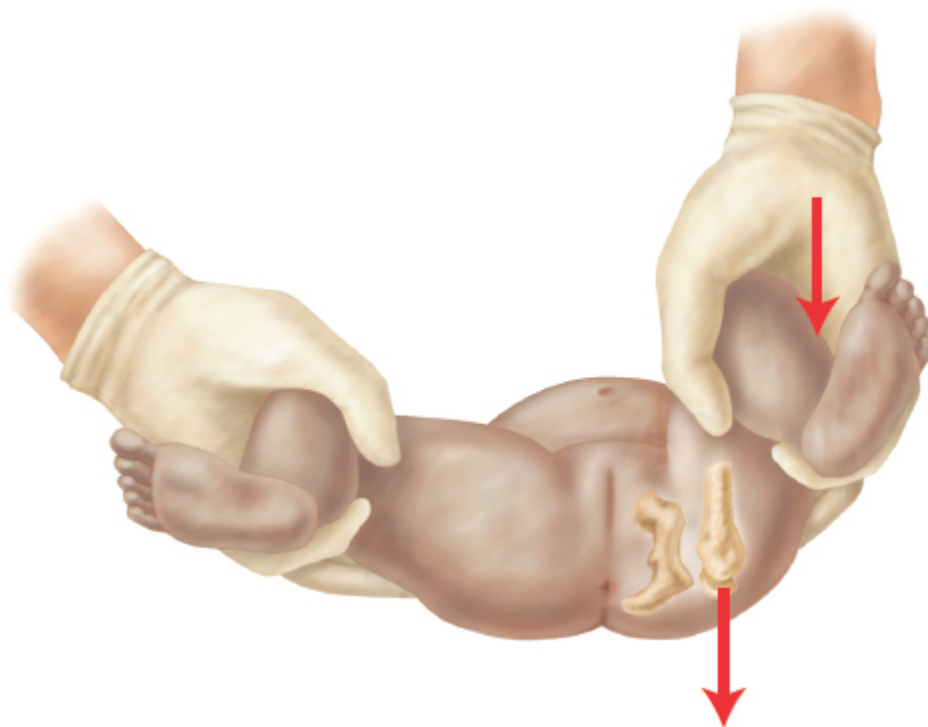

FIGURE 25-38. Barlow test, direction of force.

A positive Barlow sign is not diagnostic of a dysplastic hip but indicates laxity and a potentially dislocatable hip; the baby needs to be followed closely or obtain an ultrasound or refer to a

specialist. If you feel the head of the femur slipping out onto the posterior lip of the acetabulum, this constitutes a *positive Barlow sign*. If you feel this dislocation movement, abduct the hip by pressing with your index and middle fingers back inward and feel for the movement of the femoral head as it returns to the hip socket.

Children older than age 3 months may have a negative Ortolani or Barlow sign and still have a *dislocated hip* due to tightening of the hip muscles and ligaments.; in these children limited abduction is concerning for developmental dysplasia of the hip.

Test for femoral shortening using the *Galeazzi* or *Allis sign*. Place the feet (with knee flexed and sacrum flat on the table) together and note any difference in knee heights.

Examine a newborn or infant's *legs and feet* to detect developmental abnormalities. Assess symmetry, bowing, and torsion of the legs. There should be no discrepancy in leg length. It is common for normal infants to have asymmetric thigh skin folds, but if you do detect asymmetry, make sure you perform the instability tests because dislocated hips are commonly associated with this finding.

Severe bowing of the knees can be normal, but it can also be due to *rickets* or *Blount disease*. The most common cause of bowing is tibial torsion (see below).

Most newborns are *bowlegged*, reflecting their curled-up intrauterine position.

Some normal infants exhibit twisting or *torsion of the tibia* inwardly or outwardly on its longitudinal axis. Parents may be concerned about a toeing in or toeing out of the foot and an awkward gait, all of which are usually normal. *Tibial torsion usually corrects itself during the second or third year of life after months of weight bearing.*⁴³

Pathologic tibial torsion occurs only in association with *deformities of the feet or hips*.

Examine the feet of newborns and infants. *At birth, the feet may appear deformed from retaining their intrauterine positioning*, often turned inward (Fig. 25-39). You should be able to correct the feet to the neutral and even to an overcorrected position (Fig. 25-40). Scratch or stroke along the outer edge to see if the foot assumes a normal position.



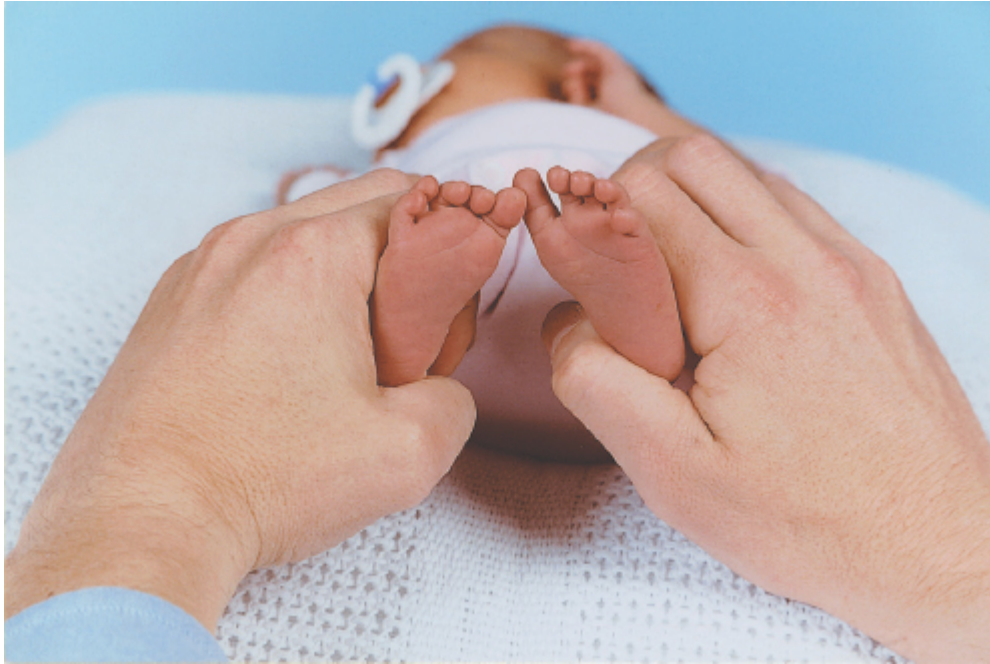

FIGURE 25-39. Assess alignment of the feet.

True deformities of the feet do not return to the neutral position even with manipulation.

The normal newborn's foot has several benign features that may initially cause concern. The newborn's foot appears flat because of a plantar fat pad. There is often inversion of the foot, elevating the outer margin (see p. 989). Other babies will have adduction of the forefoot without inversion, called *metatarsus adductus* which requires close follow-up. Still others will have adduction of the entire foot. Finally, most toddlers have some pronation during early stages of weightbearing with eversion of the foot.



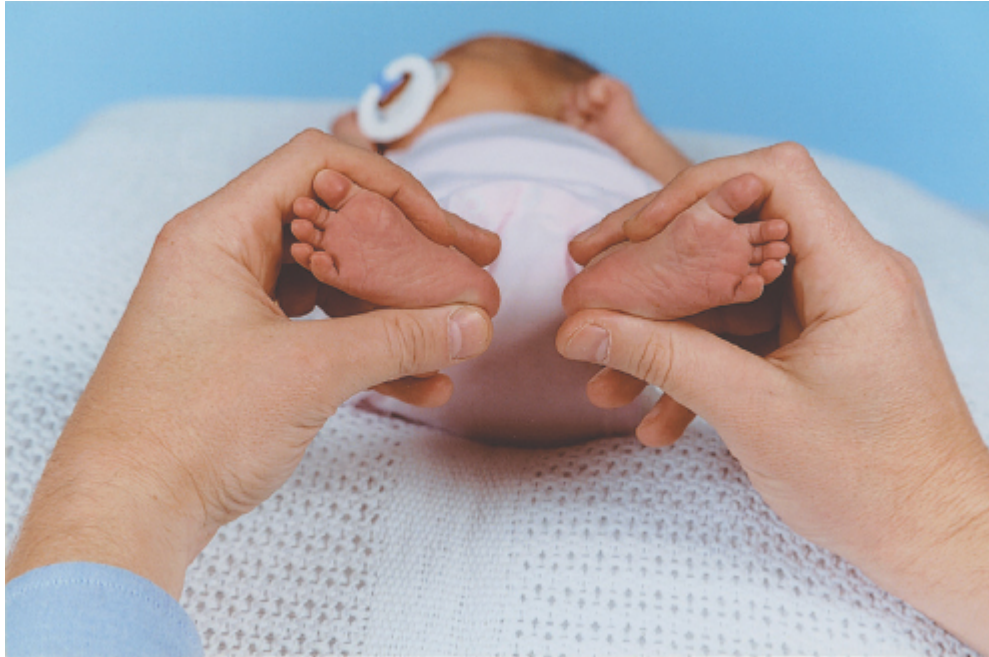

FIGURE 25-40. Assess alignment by turning to an overcorrected position.

In all of these normal variants the abnormal position can be easily overcorrected past midline. They all tend to resolve within 1 or 2 years.

The most common severe congenital foot deformity is talipes equinovarus or *clubfoot*.

See Table 25-14, Common Musculoskeletal Findings in Young Children, p. 1077.

Nervous System.

The examination of the nervous system in infants includes techniques that are highly specific to this particular age group. Unlike many neurologic abnormalities in adults that produce asymmetric localized findings, neurologic abnormalities in infants often present as developmental abnormalities such as failure to do age-appropriate tasks. Therefore, the neurologic and developmental examinations need to proceed together. A developmental abnormality should prompt you to pay particular attention to the neurologic examination.

Signs of severe neurologic disease in infants include extreme irritability, persistent asymmetry of posture, persistent extension of extremities, constant turning of the head to one side, marked

extension of the head, neck, and extremities (*opisthotonus*), severe flaccidity, limited response to pain, and sometimes seizures.

The neurologic screening examination of all newborns should include assessment of mental status, gross motor function, tone, cry, deep tendon reflexes, and primitive reflexes. More detailed examination of cranial nerve function and sensory function are indicated if you suspect any abnormalities from the history or screening.⁴⁵

Subtle neonatal behaviors such as fine tremors, irritability, and poor self-regulation may indicate *withdrawal from nicotine or opioids*.

The neurologic examination can reveal extensive disease but will not pinpoint specific functional deficits or minute lesions.

Mental Status. Assess the *mental status* of newborns by observing the newborn activities discussed in [Box 25-7](#) on p. 947. Make sure you test the newborn during alert periods. A detailed description of the assessment of development follows.

Persistent irritability in the newborn may be a sign of *neurologic insult* or may reflect a variety of *metabolic, infectious, or other constitutional abnormalities*, or environmental conditions such as *drug withdrawal*.

Motor Function and Tone. Assess the *motor tone* of newborns and infants, first by carefully observing their position at rest and testing their resistance to passive movement.

Further, assess *tone* as you move each major joint through its range of motion, noting any spasticity or flaccidity. Hold the baby in your hands ([Fig. 25-41](#)) to determine whether the tone is normal, increased, or decreased. A baby with normal tone has normal response to vertical suspension, as in the figure, and won't "slip through the hands" without the examiner grasping the back of the infant. *Either increased or decreased tone*

may indicate intracranial disease although such disease is usually accompanied by a number of other signs.



FIGURE 25-41. Assessing motor tone.

Newborns with hypotonia often lie in a frog-leg position, with arms flexed and hands near the ears. A hypotonic infant would almost slip through the examiner's hands in Figure 25-41. Hypotonia can be caused by a variety of central nervous system abnormalities and disorders of the motor unit.

Sensory Function. You can test for *sensory function* of the newborn in only a limited way. Test for pain sensation by flicking the infant's palm or sole with your finger. Observe for withdrawal, arousal, and change in facial expression. Do not use a pin to test for pain.

If changes in facial expression or cry follow a painful stimulus but no withdrawal occurs, weakness or *paralysis* may be present.

Cranial Nerves. The *cranial nerves* of the newborn or infant can be tested. Box 25-25 provides useful strategies.

Abnormalities in the cranial nerves can suggest an intracranial lesion such as hemorrhage or a congenital malformation (or alternatively peripheral nervous system problems).

Box 25-25. Strategies to Assess Cranial Nerves in Newborns and Infants

Cranial Nerve		Strategy
I	Olfactory	Very difficult to test
II	Visual acuity	Have infant regard your face and look for facial response and tracking.
II, III	Response to light	Darken room, raise infant to sitting position to open eyes. Use light and test for <i>optic blink reflex</i> (blink in response to light). Use the otoscope's light (without speculum) to assess pupillary responses.
III, IV, VI	Extraocular movements	Observe how well the infant tracks your smiling face (or a bright light) and whether the eyes move together.
V	Motor	Test rooting reflex. Test sucking reflex (watch infant suck breast, bottle, or pacifier) and strength of suck.
VII	Facial	Observe infant crying and smiling; note symmetry of face.
VIII	Acoustic	Test acoustic blink reflex (blinking of both eyes in response to a loud noise). Observe tracking in response to sound.
IX, X	Swallow	Observe coordination during swallowing.
	Gag	Test for gag reflex.
XI	Spinal accessory	Observe symmetry of shoulders.
XII	Hypoglossal	Observe coordination of sucking, swallowing, and tongue thrusting. Pinch nostrils; observe reflex opening of mouth with tip of tongue to midline.

Congenital facial nerve palsy can result from birth trauma or developmental defects.

Dysphagia, or difficulty in swallowing, can occasionally be due to injury to cranial nerve IX, X, and XII.

Deep Tendon Reflexes. The *deep tendon reflexes* are present in newborns but may be difficult to elicit and may vary in their intensity because the corticospinal pathways are immature. Their exaggerated presence or their absence has little diagnostic significance, unless this response is different from results of previous testing or extreme responses are observed or they are very asymmetric.

A progressive increase in deep tendon reflexes during the first year of life may indicate central nervous system disease such as cerebral palsy, especially if it is coupled with increased tone. Another common pattern of presentation is central hypotonia followed by progressively increased tone.

Use the same techniques to elicit deep tendon reflexes as you would for an adult. You can substitute your index or middle finger for the reflex hammer as shown in [Figure 25-42](#).



FIGURE 25-42. Assessing deep tendon reflexes with finger.

As in adults, asymmetric reflexes suggest a lesion of the peripheral nerves or spinal segment or can be due to an intracranial lesion.

The triceps, brachioradialis, and abdominal reflexes are difficult to elicit before 6 months of age. The *anal reflex* or “*anal wink*” is present at birth and important to elicit if a spinal cord lesion is suspected. This reflex is a contraction of the external anal sphincter when the examiner touches the skin near the anus.

An absent anal reflex suggests loss of innervation of the external sphincter muscle caused by a spinal cord abnormality such as a congenital anomaly (e.g., spina bifida), tumor, or injury.

In newborns, a *positive Babinski response* to plantar stimulation (dorsiflexion of big toe and fanning of other toes) can be elicited and may persist for several months.

In order to best elicit the ankle reflex of an infant, grasp the infant’s malleolus with one hand and abruptly dorsiflex the ankle (Fig. 25-43). You

may note rapid, rhythmic plantar flexion of the newborn's foot (*ankle clonus*) in response to this maneuver. Up to 10 beats are normal in newborns and young infants; this is *unsustained ankle clonus*.



FIGURE 25-43. Assessing ankle reflexes.

When the contractions are continuous (*sustained* ankle clonus), central nervous system disease should be suspected.

A newborn who is irritable, jittery and has tremors, hypertonicity, and hyperactive reflexes may have drug withdrawal from maternal substance use during pregnancy. *Neonatal abstinence syndrome* results from the use of opioids by the mother while pregnant. In addition to the signs listed above, the newborn may also have autonomic signs, as well as poor feeding and seizures.




Primitive Reflexes. Evaluate the newborn's and infant's developing central nervous system by assessing *infantile automatisms*, called *primitive reflexes*. These develop during gestation, are generally demonstrable at birth, and disappear at defined ages. Abnormalities in these primitive reflexes suggest neurologic disease and merit more intensive investigation.⁴⁶






A neurologic or developmental abnormality is suspected if primitive reflexes are:

- Absent at appropriate age
- Present longer than normal
- Asymmetric
- Associated with posturing or twitching

The most important primitive reflexes are illustrated in [Box 25-26](#).

Box 25-26. Primitive Reflexes

Primitive Reflex		Maneuver	Ages
Palmar Grasp Reflex		Place your fingers into the infant's hands and press against the palmar surfaces. The infant will flex all fingers to grasp your fingers.	Birth to 3–4 months
Plantar Grasp Reflex		Touch the sole at the base of the toes. The toes will curl.	Birth to 6–8 months
Rooting Reflex		Stroke the perioral skin at the corners of the mouth. The mouth will open and the infant will turn the head toward the stimulated side and suck.	Birth to 3–4 months
Moro Reflex (Startle)		Hold the infant supine, supporting the head, back,	Birth to 4 months

Reflex)		and legs. Abruptly lower the entire body about 1 foot. The arms will abduct and extend, hands will open, and legs will flex. The infant may cry.	
Asymmetric Tonic Neck Reflex		With the infant supine, turn head to one side, holding jaw over shoulder. The arms/legs on side to which head is turned will extend while the opposite arm/leg will flex. Repeat on other side.	Birth to 2–3 months
Trunk Incurvation (Galant) Reflex		Support the infant prone with one hand and stroke one side of the back 1 cm from midline, from shoulder to buttocks. The spine will curve toward the stimulated side.	Birth to 3–4 months
Landau Reflex		Suspend the infant prone with one hand. The head will lift up, and the spine will straighten.	Birth to 6 months
Parachute Reflex		Suspend the infant prone and slowly lower the head toward a surface. The arms and legs will extend in a protective fashion.	8 months and does not disappear
Positive		Hold the infant around the	Birth or 2 months

Support
Reflex



trunk and lower until the feet touch a flat surface. The hips, knees, and ankles will extend, the infant will stand up, partially bearing weight, sagging after 20–30 seconds.

until 6 months

Placing and
Stepping
Reflexes



Hold the infant upright as in positive support reflex. Have one sole touch the tabletop. The hip and knee of that foot will flex and the other foot will step forward. Alternate stepping will occur.

Birth (best after 4 days; variable age to disappear)

Persistence of palmar grasp reflex beyond 4 to 6 months suggests pyramidal tract dysfunction.

Persistence of clenched hand beyond 2 months suggests central nervous system damage, especially if fingers overlap the thumb.

Persistence of plantar grasp reflex beyond 8 months suggests pyramidal tract dysfunction.

Absence of rooting indicates severe generalized or central nervous system disease.

Persistence beyond 4 months suggests neurologic disease (e.g., cerebral palsy); persistence beyond 6 months strongly suggests it.

Asymmetric response suggests fracture of clavicle or humerus or brachial plexus injury.

Persistence beyond 3 months suggests asymmetric central nervous system development and sometimes predicts the development of cerebral palsy.

Absence suggests a transverse spinal cord lesion or injury.

Persistence may indicate delayed development.

Persistence may indicate delayed development.

Delay in appearance may predict future delays in voluntary motor development.

Lack of reflex suggests hypotonia or flaccidity.

Fixed extension and adduction of legs (scissoring) suggests spasticity from neurologic disease, such as cerebral palsy.

Absence of placing may indicate paralysis.

Newborns born by breech delivery may not have a placing reflex

Developmental Assessment. By observation and play with the infant, you can both do a developmental screening examination and an assessment for gross motor and (for older infants) fine motor achievement (Box 25-27). Infants who have developmental delay may have abnormalities on the neurologic examination because much of the examination is based on age-specific norms.

Box 25-27. Abnormalities Detected while Observing Play

Behavioral*

Poor parent–child interactions
Sibling rivalry
Inappropriate parental discipline
“Difficult temperament”

Social or Environmental

Parental stress, depression
Risk for abuse or neglect

Neurologic

Developmental	Weakness
Gross motor delay	Abnormal posture
Fine motor delay	Spasticity
Language delay (expressive or receptive)	Clumsiness
Delay in social or emotional tasks	Attentional problems, hyperactivity
	Autistic features
	Musculoskeletal abnormalities

*Note: The child's behavior during the visit may not represent typical behavior but your observations may serve as a springboard for discussion with parents.

Specifically, look for *weakness* by observing sitting, standing, and transitions. Note *station*, or the posture of sitting or standing. Assess fine motor development in older infants in a similar way, combining the neurologic and developmental examination. Key milestones include the development of the pincer grasp, ability to manipulate objects with the hands, and more precise tasks, such as building a tower of cubes or scribbling. Fine and gross motor development progresses in a proximal to distal direction.

Many causes of developmental delay exist but often no cause is identified. Etiologies include *prenatal* (genetic, central nervous system, congenital hypothyroidism), *perinatal* (preterm, asphyxia, infection, trauma), and *postnatal* (trauma, infection, toxin, abuse).

In addition, since some neurologic abnormalities produce deficits or slowing in cognitive and social development, one can assess the infant's cognitive and social-emotional developmental domains as you proceed with the comprehensive neurologic and developmental examination.

Developmental delay across more than one domain (e.g., motor plus cognitive) suggests more severe disease.

Refer to the developmental milestones in [Box 25-5](#) on p. 944 and to the items on a standardized developmental screening instrument to learn which age-specific developmental tasks to evaluate.

RECORDING YOUR FINDINGS

The format of the clinical record is the same for both children and adults. Although the sequence of the physical examination may vary, convert your clinical findings into the same order of the traditional written or electronic format.

Initially, you may use sentences to describe your findings; later you will use phrases. The style here contains phrases appropriate for most write-ups. As you read through this write-up, you will note some atypical findings. Try to test yourself. See if you can interpret these findings. You will also note the modifications necessary to accommodate reports from the parent.

Since the structure and sequence of the write-up for the newborn or infant history and physical examination mirrors the write-up for young children, use the example shown on page 993. The key elements of the history shown in [Box 25-4](#) on page 942 could be used as a guide for the write-up of the history.

HEALTH PROMOTION AND COUNSELING: EVIDENCE AND RECOMMENDATIONS

The AAP and the group Bright Futures¹⁹ recommend health supervision visits for infants below 1 year of age at the following ages: at birth, at 3 to 5 days, by 1 month, and at 2, 4, 6, 9, and 12 months ([Fig. 25-44](#)). This is called the *Infant Periodicity Schedule*. Health supervision visits provide opportunities to answer questions for parents, assess the infant's growth and development, perform a comprehensive physical examination, and provide anticipatory guidance. Age-appropriate anticipatory guidance includes healthy habits and behaviors, social competence of caregivers, parenting techniques, family relationships, and community interactions.

Regular visits provide an opportunity to plot a course for healthy and successful development. Infants generally are well during these visits, enhancing the quality of the experience. Parents are usually receptive to suggestions about health promotion which can have major, long-term influences on the child and family. Strong interviewing skills are necessary as you discuss strategies to optimize the health and well-being of their

infants. Adjust the content to the appropriate developmental level of the infant. As an exercise, review the critical components of a health supervision visit for a 6-month-old in [Box 25-28](#).



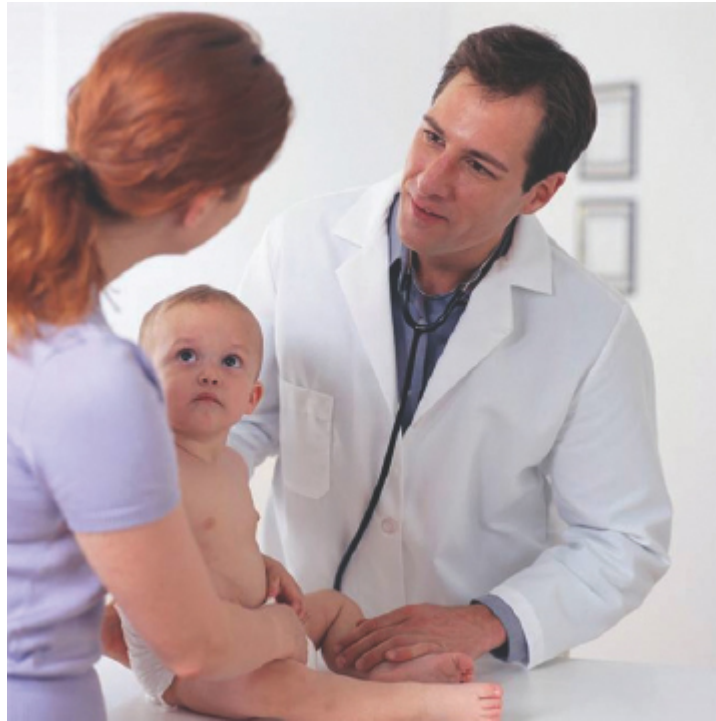

FIGURE 25-44. Regular health supervision serves many purposes.

Box 25-28. Components of a Health Supervision Visit for a 6-Month-Old

Discussions with Parents

- Address parents' concerns/questions
- Provide advice
- Obtain social history
- Assess development, nutrition, sleep, elimination, safety, oral health, family relationships, stressors, parenting beliefs, community factors

Physical Examination

- Perform a careful examination, including growth parameters with percentiles for age

Screening Tests

- Vision and hearing (by examination)
- Screen for social risk factors

Immunizations

- See schedule (AAP or CDC website)

Anticipatory Guidance

Healthy Habits and Behaviors

- Injury and illness prevention
- Use infant seat, watch for rolling, caution on walkers, poisons, tobacco exposure
- Nutrition
- Breastfeeding or bottle, iron supplementation with Vitamin D if needed, solids, no juice, prevent choking, overfeeding
- Oral health
- No bottle in bed, fluoride, brushing teeth

Parent–Infant Interaction

Developmental Assessment

- Use a standardized developmental instrument to measure milestones
- Assess milestones by history
- Assess milestones by examination

- Promoting development (talk, read, sing, music, play)

Family Relationships

- Time for self; babysitters

Community Interaction

- Childcare, resources

PRESCHOOL AND SCHOOL-AGED CHILDREN—HEALTH HISTORY: GENERAL APPROACH

Children are usually accompanied by a parent or caregiver (Fig. 25-45). Even when alone in the examination room, they are often seeking health care at the request of their parent (Fig. 25-46). Indeed, the parent is usually sitting in the waiting room. When interviewing a child, you need to consider the needs and perspectives of both the child and the caregivers.



FIGURE 25-45. Pediatrician examining baby boy who is accompanied by his mother. (Used with permission from Shutterstock. By Lordn.)



FIGURE 25-46. Examining a child's throat. (Used with permission from Shutterstock. By Business plus.)

Establishing Rapport

Begin the interview by greeting and establishing rapport with each person present (Fig. 25-47). Refer to the child by name rather than by “him” or “her.” Families come in many varieties—these include traditional families, single parents, separated/divorced parents, blended, same-sex parents, kinship families, foster families, and adoptive families so clarify the role or relationship of all of the adults and children. “Now, are you Jimmy’s grandmother?” “Please help me by telling me Jimmy’s relationship to everyone here.” Address the parents as “Mr. Smith” or “Ms. Smith” rather than by their first names or “Mom” or “Dad.” When the family structure is not immediately clear, you may avoid embarrassment by asking directly about other members. “Who else lives in the home?” “Who is Jimmy’s father?” “Do you live together?” Do not assume that just because parents are separated, only one parent is actively involved in the child’s life.



FIGURE 25-47. Establishing rapport enables more effective evaluation.

Use your personal experiences with children to guide how you interact in a health care setting. To establish rapport, meet children on their own level. Eye contact on their level, participating in playful engagement, and talking about what interests them are good strategies. Ask children about their clothes, toys, favorite book or TV show, or their adult companion in an enthusiastic but gentle style. Spending time at the beginning of the interview to calm and connect with an anxious child can put both the child and the caregiver at ease.

Working with Families

One challenge when several people are present is deciding to whom to direct your questions. **While eventually you need to get information from both the child and the parent, it is useful to start with the child.**

Asking simple open-ended questions like “Are you sick? . . . Tell me about it,” followed by more specific questions, often provides much of the clinical data. The parents can then verify the information, add details that give you the larger context, and identify other issues you need to address. Sometimes children are embarrassed to begin, but once the parent has started the

conversation, direct questions back to the child. Characterize symptom attributes as for adults.

“Your mom tells me that you get stomachaches. Tell me about them.”

“Show me where you get the pain. What does it feel like?”

“Is it sharp like a pinprick, or does it ache?”

“Does it stay in the same spot, or does it move around?”

“What helps make it go away? What makes it worse?”

“What do you think causes it?”

The presence of family members allows you to observe how they interact with the child. A child may be able to sit still or may get restless and start fidgeting. Watch how the parents set, or fail to set, limits when needed.

Multiple Agendas

Each individual in the room, including the clinician, may have a different idea about the nature of the problem and what needs to be done about it (Fig. 25-48).



FIGURE 25-48. Pediatrician, parent, and patient sometimes have differing agendas.
(Used with permission from Shutterstock. **A.** By fizkes. **B.** By mangostock. **C.** By fizkes.)

Discover as many of these perspectives and agendas as possible. Family members who are not present (e.g., the absent parent or grandparent) may

also have concerns. Ask about those concerns, too. *“If Suzie’s father were here today, what questions or concerns would he have?” “Have you, Mrs. Jones, discussed this with your mother or anyone else?” “What does she think?”*

For example, Mrs. Gonzalez brings MaryAnn in for abdominal pain because she is worried that MaryAnn may have an ulcer and also poor eating habits. MaryAnn is not worried about the belly pain but is uneasy about the changes in her body and about getting fat. Mr. Gonzalez thinks that MaryAnn’s schoolwork is not getting enough attention. You, as the clinician, need to balance these concerns with what you see as a healthy 12-year-old girl in early puberty with some mild functional abdominal pain and concern for possible emerging obesity.

Your goals need to include uncovering the concerns of each person and helping the family to be realistic about the range of “normal.”

Family as a Resource

In general, family members provide most of the care and are your natural allies in promoting the child’s health. Being open to a wide range of parenting behaviors helps to make this alliance. Raising a child reflects cultural, socioeconomic, and family practices. It is important to respect the tremendous variation in these practices. A good strategy is to *view the parents as experts in the care of their child and yourself as their consultant*. This demonstrates respect for the parents’ care and minimizes their likelihood of discounting or ignoring your advice. Parents face many challenges raising children, so practitioners need to be supportive, not judgmental. Comments like, *“Why didn’t you bring him in sooner?”* or *“What did you do that for?”* do not improve your rapport with the parent.

Statements acknowledging the hard work of parenting and praising successes are always appreciated. *“Mr. Chang, you are doing such a wonderful job with Brian. Being a parent takes so much work and Brian’s behavior here today clearly shows your efforts. We might have some suggestions for you at the end of the visit.”* Or to the child, *“Brian you are so lucky to have such a wonderful dad.”*

Hidden Agendas

As with adults, the chief complaint may not relate to the real reason the parent has brought the child to see you (Fig. 25-49). The complaint may be a bridge to concerns that may not seem like a legitimate reason to go to the clinician. Create a trusting atmosphere that allows parents to be open about all their concerns by asking facilitating questions such as:



FIGURE 25-49. Engaging parents can reveal hidden agendas.

“Do you have any other concerns about Randy?”

“Was there anything else that you wanted to tell/ask me today?”

SURVEILLANCE OF DEVELOPMENT: EARLY CHILDHOOD: 1 TO 4 YEARS

Physical Development

After infancy, the rate of physical growth slows by approximately half. *After 2 years, toddlers gain about 2 to 3 kg and grow 5 cm per year.* Physical changes are impressive characterized by leaner but a more muscular bulk.

Gross and fine motor skills also develop quickly. Almost all children walk by 15 months, run well by 2 years, and pedal a tricycle and jump by 4 years. Fine motor skills develop through neurologic maturation and play (Fig. 25-50). The 18-month-old who scribbles becomes a 2-year-old who draws lines and then a 3-year-old who copies a circle; 4-year-olds can draw a simple person with a couple of body parts and can start to copy simple capital letters.



FIGURE 25-50. Fine motor skills develop along with cognition.

Cognitive and Language Development

Toddlers move from sensorimotor learning (through touching and looking) to symbolic thinking, solving simple problems, remembering songs, and engaging in imitative play. Language develops with extraordinary speed. An 18-month-old with 10 to 20 words becomes a 2-year-old with two to three word sentences, and a 3-year-old who converses well. By 4 years, preschoolers form complex sentences. They remain preoperational, however—that is, without sustained logical thought processes. You can ask children older than 3 years to draw a picture or copy objects and then discuss their pictures to test simultaneously for fine motor coordination, cognition, and language.

Distinguish between isolated delays in one aspect of development (e.g., coordination or language) and more generalized delays that occur in several components. The latter

is more likely to reflect global neurologic disorders such as *cognitive disability* that can have many etiologies.

Social and Emotional Development.

Toddlers develop rapidly from beginning to pretend play, to mostly parallel play, to imitating adult actions and really pretending and imagining. New intellectual pursuits are surpassed only by an emerging drive for independence (Fig. 25-51). Because toddlers are impulsive and have poor self-regulation, temper tantrums are common. Self-regulation is an important developmental task with a wide range of normal (Box 25-29).



FIGURE 25-51. Individual personalities emerge as the intellect grows.

Box 25-29. Developmental Milestones: 1 to 5 Years

Age	Gross Motor	Fine Motor	Language	Social–Emotional
12 months	Stands independently Starts taking first steps	Scribbles Hold crayon Makes tower with 2 cubes	Says one word with meaning Points to get objects Follows one-step commands with gestures	Shows objects to parents to share

15 months	Stoops to pick up toys Climbs on furniture Runs stiff legged	Uses spoon with some spilling Places 10 cubes in cup Turns pages in book	Uses 3–5 words Mature jargon speech Points to one body part	Shows empathy Gives hugs on request
18 months	Creeps down stairs Runs well	Makes 4-cube tower Imitates vertical stroke	Uses 10–25 words Points to three body parts Points to self, familiar people	Engages in pretend play
24 months	Walks downstairs holding rail, with both feet on one step Kicks ball	Imitates horizontal line Opens door knob Sucks through straw	Uses 2-word sentences Uses 50+ words Has 50% intelligibility Refers to self by name	Parallel play
30 months	Walks up stairs, holding on, alternating feet Jumps in place	Makes tower with 8 cubes Can wash hands, brush teeth with help	Refers to self with correct pronoun Understands action words (sleeping, eating, playing) Understands prepositions	Imitates adult actions (cooking, talking on phone, cleaning)
3 years	Goes up stairs without holding on, alternating feet Pedals tricycle	Copies circle Strings small beads Draws a 2–3 part person	Uses 3-word sentences, Has 75% intelligibility Understands negatives Knows own gender	Starts to share Imaginative play Fears imaginary things
4 years	Balances on one foot for 8 seconds Throws ball overhand Catches bounced ball	Copies square Goes to the toilet alone Draws a 4–6 part person	Speaks with 100% intelligibility Follows three-step commands Understands adjectives	Has a preferred friend Labels feelings Group play
5 years	Walks down stairs, alternating feet Hops on one foot Skips	Copies triangle Cuts with scissors Writes first name	Speaks in 6–8 word sentences, can count to 10, knows colors Knows telephone number Retells story with clear beginning, middle, end Enjoys rhyming words	Has a group of friends Apologizes for mistakes

Sources: Scharf R et al. *Pediatr Rev.* 2016;37(1); Gerber RJ et al. *Pediatr Rev.* 2010;31(7):267–277; Wilks T et al. *Pediatr Rev.* 2010;31(9):364–367; Gerber RJ et al. *Pediatr Rev.* 2011;32(12):533–536.

SURVEILLANCE OF DEVELOPMENT: MIDDLE CHILDHOOD, 5 TO 10 YEARS

Middle childhood is an active period of growth and development (Box 25-30). *Goal-directed exploration increased physical and cognitive abilities, and achievements by trial and error* mark this stage.

Box 25-30. Developmental Tasks during Middle Childhood

Task	Characteristic	Healthcare Needs
Physical	Enhanced strength and coordination Competence in various tasks and activities	Screening for strengths, assessing problems Involving parents Support for disabilities Anticipatory guidance: safety, exercise, nutrition, sleep
Cognitive	“Concrete operational”: focus on the present Achievement of knowledge and skills, self-efficacy	Emphasis on short-term consequences Support; screening for skills and school performance
Social	Achieving good “fit” with family, friends, school Sustained self-esteem Evolving self-identity	Assessment, support, advice about interactions including peer relationships Support, emphasis on strengths Understanding, advice, support

Physical Development

Children grow steadily but more slowly. Strength and coordination improve dramatically with more participation in activities (Fig. 25-52). This is also when children with physical disabilities or chronic illnesses become more aware of their limitations.

Cognitive and Language Development

Children become “*concrete operational*”—capable of limited logic and more complex learning. They remain rooted in the present with little ability to understand consequences or abstractions. School, family, and environment greatly influence learning (Fig. 25-53). A major developmental task is *self-efficacy*, or the child’s belief in their ability to thrive in different situations. Language becomes increasingly complex.



FIGURE 25-52. Physical abilities rapidly progress in early childhood.

Among school-aged children, the best test for development is their school performance. You can obtain school records or psychological testing results, obviating the need for the clinician to formally test an older child's development. Delayed or disordered development in early childhood can lead to early school failure as well as social, behavioral, and emotional problems.

Social and Emotional Development

Children become progressively more independent, initiating activities and enjoying accomplishments. Achievements are critical for self-esteem and developing a “fit” within major social structures—family, school, and peer activity groups. Guilt and poor self-esteem also may emerge. Family and

environment contribute enormously to the child's self-image. Moral development remains simple and concrete with a clear sense of "right and wrong."



FIGURE 25-53. A child's cognitive development is shaped by family relationships.

PHYSICAL EXAMINATION: GENERAL APPROACH

An important aspect of examining children is that parents are usually watching and taking part in the interaction, providing you the opportunity to observe the parent-child interaction. Note whether the child displays age-appropriate behaviors.

Assess the “goodness of fit” between parents and child. Although some abnormal interactions may result from the unnatural setting of the examination room, others may be a consequence of interactional problems. Careful observation of the child’s interactions with parents and the child’s unstructured play in the examination room can reveal *abnormalities in physical, cognitive, and social development or issues with parent–child relationship*, and also provide opportunities for gentle education and anticipatory guidance.

Normal toddlers are occasionally alarmed at the examiner. Some will be uncooperative but most eventually warm up to you. If this behavior continues or is not developmentally appropriate, there may be an *underlying behavioral or developmental abnormality*. Older, school-aged children have more self-control and prior experience with clinicians and are generally cooperative with the examination.

Assessing Younger Children

One challenge in examining children in this age group is avoiding a physical struggle, a crying child, or a distraught parent. Accomplishing this successfully is one aspect of the “art of medicine” in the practice of pediatrics.

Gain the child’s confidence and allay the child’s fears from the start of the encounter. Your approach will vary with the circumstances of the visit. As an example, you can start a visit with a preschooler by having a cleaned toy to play with or giving the child a book as a gift. A health supervision visit allows greater rapport than a visit when the child is ill.

The child should remain dressed during the interview to minimize the child’s apprehension. It also allows you to interact more naturally and observe the child playing, interacting with the parents, and undressing and dressing.

Toddlers who are of 9 to 15 months may have *stranger anxiety*, a fear of strangers that is developmentally normal. It signals the toddler’s growing awareness that the stranger is new. You should not approach these toddlers quickly, and you might want to avoid direct eye contact initially with the toddler. Play can help the child warm up to you. Make sure they remain

solidly in their parent's lap throughout much of the examination and that the parent remains close when the child is on the examination table.

Engage children in age-appropriate conversation. Ask simple questions about their illness or toys. Compliment their appearance or behavior, tell a story, or play a simple game ([Fig. 25-54](#)). If a child is shy, turn your attention to the parent to allow the child to warm up gradually. Also, sometimes the parent is anxious. Helping the parent relax or asking them to help by reading to the child or playing with the child can help relax everyone in the examination room.

With certain exceptions, physical examination does not require use of the examining table; it can be done with the child in a parent's lap. The key is to engage the child's cooperation. For young children who resist undressing, expose only the body part being examined. When examining siblings, begin with the oldest child who is more likely to cooperate and set a good example. Approach the child pleasantly. Explain each step as you perform it. Continue conversing with the family to provide distraction.



FIGURE 25-54. Engaging children in play is sometimes part of the assessment.

Plan the examination to start with the least distressing procedures and end with the most distressing ones, usually involving the throat and ears. Begin with parts that can be done with the child sitting such as examining the eyes or palpating the neck. Lying down may make a child feel vulnerable, so change positions with care. Once a child is supine, begin with the abdomen, saving throat and ears or genitalia for last. You may need a parent's help to restrain the child for examination of the ears or throat; however, use of formal restraints is inappropriate. *Patience, distraction, play, flexibility in the order of the examination, and a caring but firm and gentle approach, are all key to successfully examining the young child (Fig. 25-55).*



FIGURE 25-55. Familiarizing the child with the equipment and procedures can reduce anxiety in children.

Assessing Older Children

Examining children after they reach school age usually poses few difficulties. Although some have unpleasant memories of previous clinical encounters, most children respond well when the examiner is attuned to their developmental level.

Many children at this age are modest ([Fig. 25-56](#)). Providing gowns and leaving underwear in place as long as possible are wise approaches. Consider leaving the room while they change with their parents' help. Some children may prefer opposite-sex siblings to leave, but most prefer a parent of either sex to remain in the room. *Parents of children younger than 11 years should stay with them.* Adhere to your setting's chaperone policy.



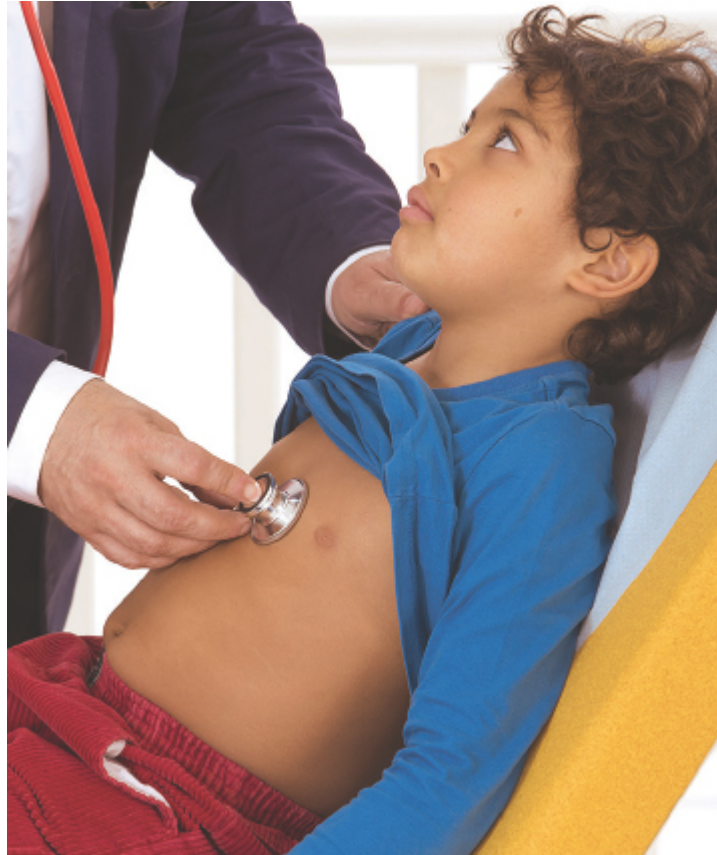

FIGURE 25-56. Clinicians need to be aware of older children's developing modesty.

TECHNIQUES OF EXAMINATION

The order of the examination now begins to follow that used for adults ([Box 25-31](#)). [Examine painful areas last and forewarn children about areas you are going to examine.](#) If a child resists part of the examination, you can return to it at the end.

Box 25-31. Tips for Examining Young Children (1- to 4-Year-Olds)

Useful Strategies for Examination

- Have the parent help you facilitate the examination (e.g., removing clothing, holding child on lap). Try to be at the child's eye level.
- Use a reassuring voice throughout the examination.
- Let the child see and touch the examination tools you will be using.

- First examine the child's toy or teddy bear, or even the parent, then the child (Fig. A).
- Let the child do some of the examination (e.g., move the stethoscope). Then go back and *"get the places we missed"* (Fig. B).
- Ask the toddler who keeps pushing you away to *"hold your hand."* Then have the toddler *"help you"* with the examination.
- *Avoid asking permission to examine a body part because you will do the examination anyway.* Instead, ask the child which ear or which part of the body he or she would like you to examine first.
- Make a game out of the examination! For example, *"Let's see how big your tongue is!"* or *"Is Elmo in your ear? Let's see!"*
- Some toddlers believe that if they can't see you, then you aren't there. Perform the examination while the child stands on the parent's lap, facing the parent.
- Hand the child an age-appropriate book and engage the child in reading.
- If 2-year-olds are holding something in each hand (such as tongue depressors), it is more difficult for them to fight or resist.
- If unable to console the child, give the child a short break.



Used with permission from Shutterstock. **A.** By SeventyFour. **B.** By Ocskay Bence.

Useful Toys and Aids

- "Blow out" the otoscope light.
- "Beep" the stethoscope on your nose.
- Make tongue-depressor puppets.
- Use the child's own toys for play.
- Jingle your keys to test for hearing.
- Shine the otoscope through the tip of your finger (or the child's finger) to show it doesn't hurt, "lighting it up," and then examine the child's ears with it.
- Use age-appropriate toys and books.

- Use a fun toy attached to the stethoscope to make it less scary.

Note: Make sure to clean toys and your stethoscope in between patients.

Reassure parents that resistance to examination is developmentally appropriate. Some embarrassed parents scold the child, compounding the problem. Involve parents in the examination. [Learn which techniques and approaches work best and are most comfortable for you.](#)

Somatic Growth

Figures 25-57 and 25-58 demonstrate somatic growth patterns in children.

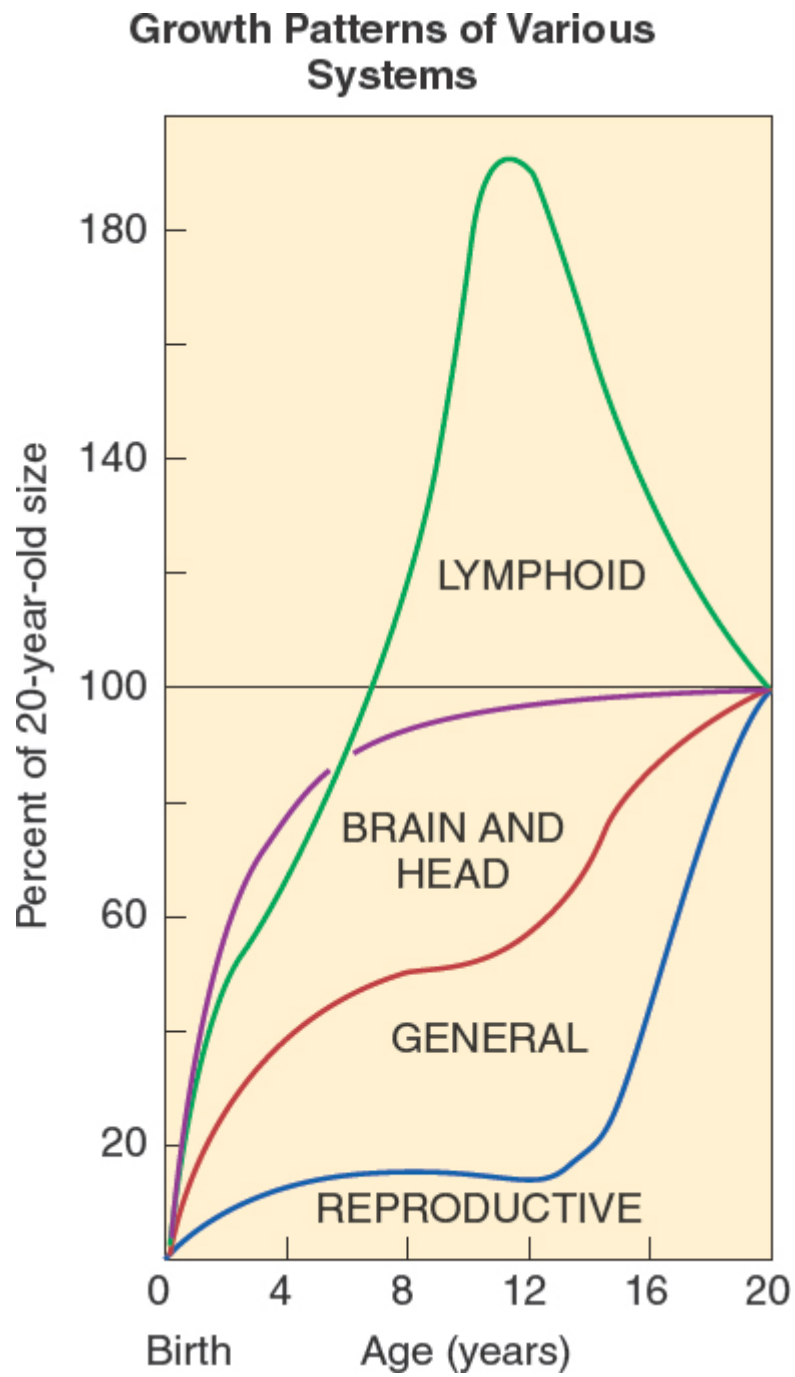

FIGURE 25-57. Growth patterns of various systems.

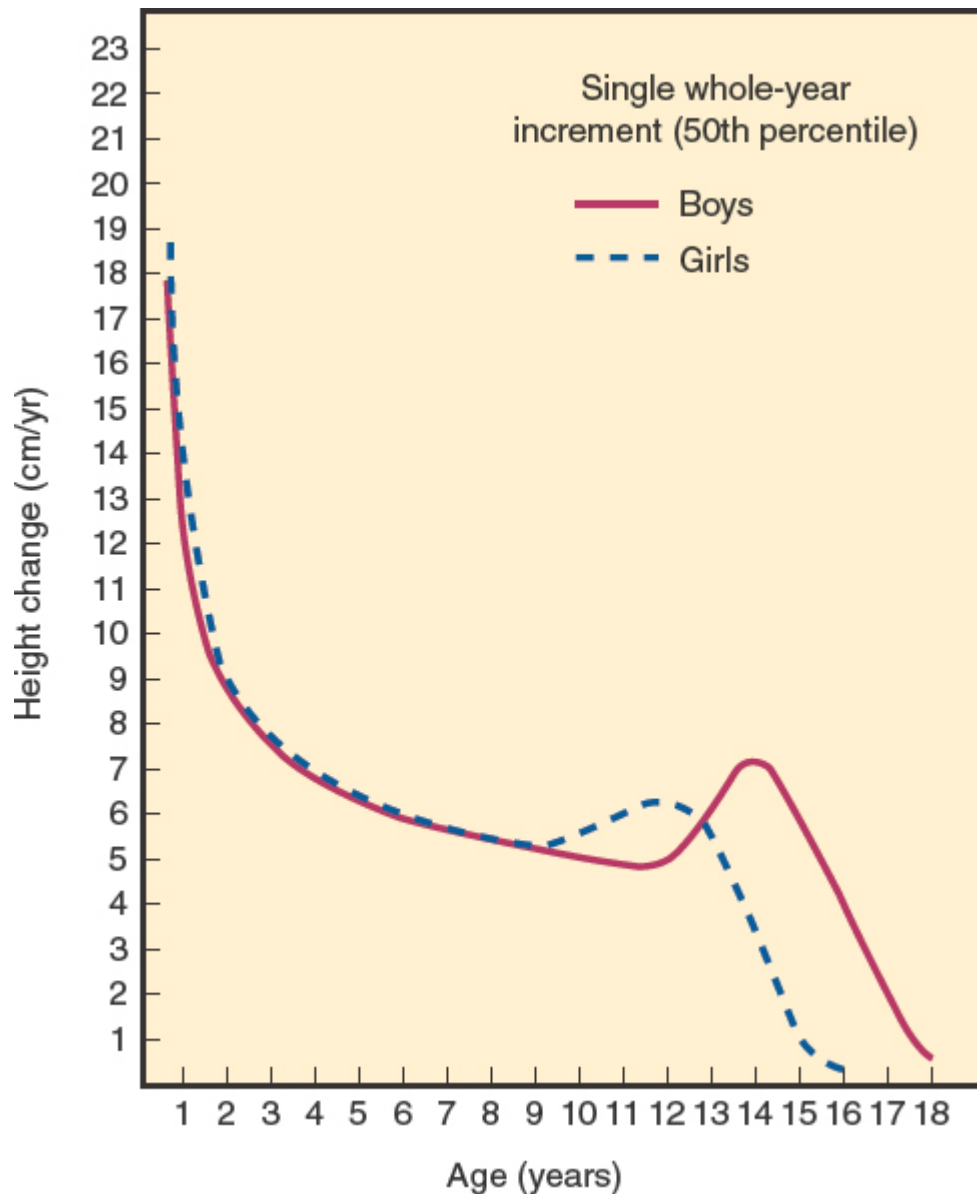

FIGURE 25-58. Velocity curves for length and height for boys and girls based on intervals of 1 year. (Reprinted from Lowrey GH. *Growth and Development of Children*. 8th ed. Year Book Medical; 1986. Copyright © 1986 Elsevier. With permission.)

Height.

For children older than 2 years measure standing height, optimally using wall-mounted stadiometers. Have the child stand with heels, back, and head against a wall or the back of the stadiometer. If using a wall with a marked ruler, make sure to place a flat board or surface against the top of the child's head and at right angles to the ruler. Stand-up weight scales with a height

attachment are not very accurate. After age 2 years children should grow at least 5 cm per year. During puberty, growth velocity increases.

Short stature, defined as height <5th percentile, can be a normal variant or caused by endocrine or other diseases. Normal variants include familial short stature and constitutional delay. Chronic diseases include growth hormone deficiency, other endocrine diseases, gastrointestinal disease, renal or metabolic disease, and genetic syndromes.

Weight.

Children who can stand should be weighed in a gown (or in clothing without shoes) on a stand-up scale. Use the same scales across successive visits to optimize comparability.

Etiologies for insufficient caloric intake causing poor growth include psychosocial, gastrointestinal, and endocrine disorders. These conditions often cause poor growth in both height and weight.

Head Circumference.

In general, head circumference is measured until the child reaches 24 months. Afterward, head circumference measurement may be helpful if you suspect a genetic or a central nervous system disorder.

Body Mass Index for Age.

Age- and sex-specific charts are now available to assess BMI in children (Box 25-32). BMI in children is associated with body fat, related to subsequent health risks for obesity.

Box 25-32. Interpreting BMI in Children	
Group	BMI-for-Age
Underweight	<5th percentile
Healthy weight	5th–85th percentile
Overweight	85th–95th percentile
Obese	≥95th percentile

Most children with exogenous obesity are also tall for their age. Children with endocrine causes of obesity tend to be short.

Childhood obesity is a major epidemic: 32% of U.S. children have a BMI greater than the 85th percentile, and 17% have a BMI in the 95th percentile or greater.³⁰

BMI measurements are helpful for early detection of obesity in children older than 2 years. BMI growth charts for children take into account differences by sex and age. Obesity is now a major childhood epidemic and it often begins before age 6 to 8 years. Consequences of childhood obesity include hypertension, diabetes, metabolic syndrome, and poor self-esteem. Childhood obesity *often leads to adult obesity and shortened lifespan*. It is helpful to give parents their child's BMI results (or show them the graph) together with information about the impact of healthy eating and physical activity.

Long-term morbidity from childhood obesity spans many organ systems, including cardiovascular, endocrine, renal, musculoskeletal, gastrointestinal, and psychological. Prevention, early detection, and aggressive management are needed.

Vital Signs

Blood Pressure.

Hypertension during childhood is more common than previously thought and it is important to recognize, confirm, and appropriately manage it.

Children have elevated blood pressure during exercise, crying, and anxiety. The procedure for measuring blood pressure was explained and demonstrated in p. 954. Most children are cooperative with blood pressure measurement. If the blood pressure is initially elevated, you can perform blood pressure readings again at the end of the examination. Leave the cuff on the arm (deflated) and repeat the reading later. Elevated readings must always be confirmed by subsequent measurements.

A very common cause of apparent hypertension is anxiety or “white-coat hypertension.” The most frequent “cause” of an

elevated blood pressure in children is probably an *improperly performed examination*, often due to an incorrect cuff size.

A proper cuff size is essential for accurate determinations of blood pressure in children. Select the blood pressure cuff as you would for adults. The bladder length of the cuff should encircle 80% to 100% of the circumference of the child's arm. The cuff's width-to-arm circumference ratio should be 0.45 to 0.55 (Fig. 25-59). *A narrower cuff falsely elevates the blood pressure reading, whereas a wider cuff lowers it and may interfere with proper placement of the stethoscope diaphragm over the artery.*



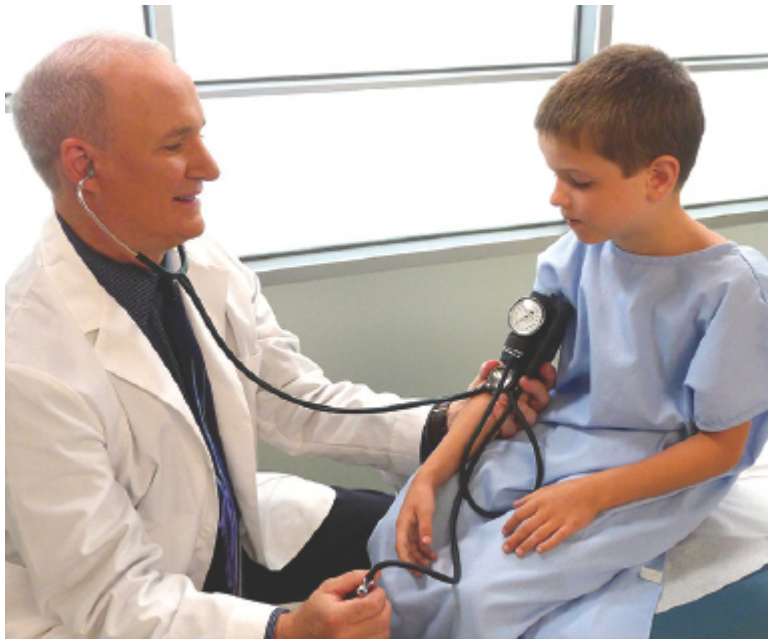

FIGURE 25-59. Blood pressure monitoring in childhood can be challenging.

With children, as with adults, the *first Korotkoff sound* indicates systolic pressure and the point at which the *Korotkoff sounds disappear* constitutes the *diastolic pressure*. At times, especially among young children with increased body fat, the Korotkoff sounds are not easily heard. Keep trying in a quiet room. If needed, you can use palpation to determine the systolic blood pressure, remembering that the systolic pressure obtained is approximately 10 mm Hg lower by palpation than by auscultation.

In children, as in adults, blood pressure readings from the thigh are approximately 10 mm Hg higher than those from the upper

arm. If they are the same or lower, *coarctation of the aorta* should be suspected.

Transient hypertension in children can be caused by some common childhood medications, including those to treat asthma (e.g., prednisone) and ADHD (e.g., methylphenidate).

In 2017, the AAP Subcommittee on screening and management of high blood pressure in children defined normal, elevated, and high blood pressure as follows, with measurements on at least three separate occasions (Box 25-33).²⁹

The epidemic of childhood obesity has also resulted in a rising prevalence of childhood hypertension.²⁹

Box 25-33. Updated Definitions of BP Categories and Stages²⁹

	For Children Age 1 to <13 years	For Children Age ≥13 years
Normal BP	<90th percentile	<120/<80 mm Hg
Elevated BP	≥90th percentile to <95th percentile or 120/80 mm Hg to <95th percentile (whichever is lower)	120/<80 to 129/<80 mm Hg
Stage 1 HTN	≥95th percentile to <95th percentile + 12 mm Hg, or 130/80 to 139/89 mm Hg (whichever is lower)	130/80 to 139/89 mm Hg
Stage 2 HTN	≥95th percentile + 12 mm Hg, or ≥140/90 mm Hg (whichever is lower)	≥140/90 mm Hg

Causes of *sustained hypertension*²⁹ in childhood include primary hypertension (with no underlying etiology) and secondary hypertension (which has an underlying etiology). Causes of secondary hypertension include obesity, renal, endocrine, and neurologic disease, vascular causes, drugs or medications, and psychological causes.

Children who have hypertension should be evaluated extensively to determine the cause. For infants and young children, a specific cause can often be found. An increasing proportion of older children and adolescents,

however, have essential or primary hypertension. In all cases it is important to repeat measurements to reduce the possibility that the elevation reflects anxiety. Sometimes, repeating measurements in school is a way to obtain readings in a more relaxed environment. *Hypertension and obesity often coexist in children. It is important not to falsely label a child or adolescent as having hypertension because of the stigma of labeling, potential limitations to activities, and possible side effects of treatment.*

Pulse Rate.

Average heart rates and normal ranges are shown in Box 25-34. Measure the heart rate over a 60-second interval.

Box 25-34. Average Heart Rate of Children at Rest³⁰

Age (Years)	Average Rate (Median)	Range (1st to 99th percentile)
1–2	110–120	88–155
2–6	100–110	65–140
6–10	75–90	52–130

Sinus bradycardia is a heart rate <100 beats per minute in infants and toddlers and <60 beats per minute in children >3 years.

Respiratory Rate.

The rate of respirations per minute ranges from 20 to 40 during early childhood and 15 to 25 during late childhood, reaching adult levels at around 15 years of age.³⁰

For young children, observe the movements of the chest wall for two 30-second intervals or over 1 minute, preferably before stimulating them. Direct auscultation of the chest or placing the stethoscope in front of the mouth is also useful for counting respirations, but the measurement may be falsely elevated if the child becomes agitated. For older children use the same technique as that used for adults.

The commonly accepted standard for tachypnea in children older than age 1 year is a respiratory rate >40 breaths per minute.

The best single physical finding for *ruling out pneumonia* is an absence of tachypnea.

Temperature.

In children, auditory canal temperature recordings are preferable because they can be obtained quickly with essentially no discomfort.

Children younger than 3 years, who appear very ill with a fever, should be evaluated for sepsis, urinary tract infection, pneumonia, or other serious infection.

Skin

After a child's first year of life, the techniques of examination are the same as those for the adult.

See Chapter 10, Skin, Hair, and Nails. Also see Table 25-4, Common Skin Lesions during Childhood, p. 1065.

Head

In examining the head and neck, tailor your examination to the child's stage of growth and development.

Even before touching the child, carefully observe the shape of the head, its symmetry, and the presence of abnormal facies. Abnormal facies may not be apparent until later in childhood; therefore, carefully examine the face as well as the head of all children.

See Table 25-6, Diagnostic Facies in Infancy and Childhood, pp. 1067–1068, which shows several diagnostic facies in childhood that reflect chromosomal abnormalities, endocrine defects, chronic illness, and other disorders.

Fetal alcohol syndrome can cause abnormal facies (p. 1067), microcephaly, and developmental delay.

Eyes

The two most important components of the eye examination for young children are to determine whether the gaze is conjugate or symmetric and to test visual acuity in each eye.

Conjugate Gaze.

Use the methods described in [Chapter 7](#) for adults to assess conjugate gaze, or the position and alignment of the eyes, and the function of the extraocular muscles. The corneal light reflex test and the cover–uncover test are particularly useful in young children ([Figs. 25-60 and 25-61](#)).



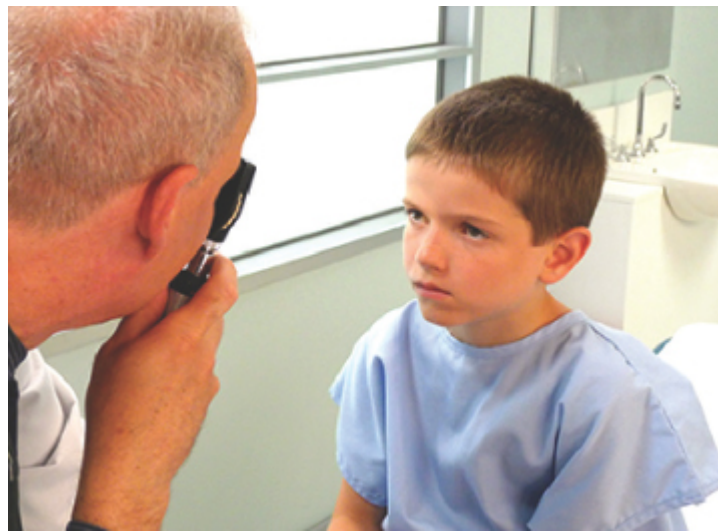

FIGURE 25-60. Corneal light reflex test.



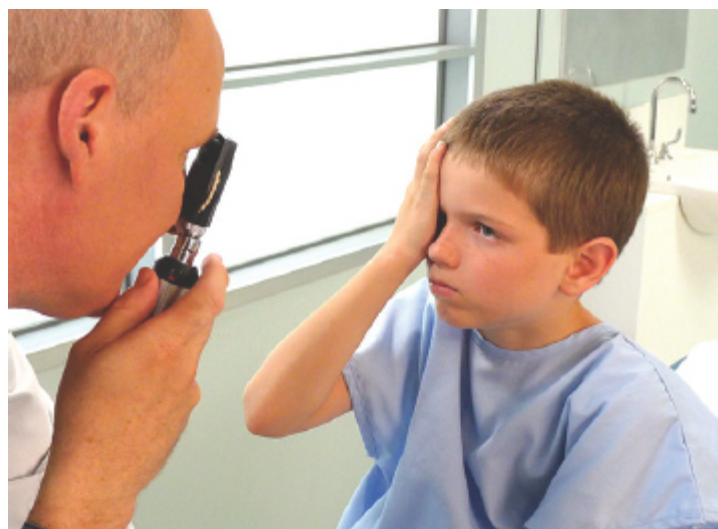

FIGURE 25-61. Cover–uncover test.

Anisometropia (eyes with significantly different refractive errors) can result in *amblyopia*, or reduced vision in an otherwise normal eye. *Amblyopia* can lead to a “lazy eye,” with permanently reduced visual acuity if not corrected early.

Strabismus (see Table 25-7, Abnormalities of the Eyes, Ears, and Mouth, p. 1069) in children requires treatment by an ophthalmologist because it can also lead to amblyopia. The common forms of strabismus in children involve horizontal deviation: nasal (“eso”) or temporal (“exo”). A *latent strabismus* (“phoria”) occurs when you disrupt fixation, whereas *manifest strabismus* (“tropia”) is present without interruption.

Perform the cover–uncover test as a game by having the young child watch your nose or tell you if you are smiling or not while you cover one of the child’s eyes. When you uncover the eye, watch for any deviation of that eye. Repeat for the other eye. Latent strabismus is indicated by movement of either eye when uncovered.

Visual Acuity.

It may not be possible to measure the *visual acuity* of children younger than 3 years who cannot identify pictures on an eye chart. For these children, the simplest examination is to assess for fixation preference by alternately covering one eye; the child with normal vision will not object, but a child with poor vision in one eye will object to having the good eye covered. Importantly, if you or the parent have any doubts about visual acuity, it is wise to refer to an optometrist or ophthalmologist because this aspect of the physical examination is insensitive (Box 25-35). In all tests of visual acuity, it is important that both eyes show the same result because of the risk for amblyopia.

Reduced visual acuity is more likely among children who were born prematurely and among those with other neurologic or developmental disorders.

Box 25-35. Visual Acuity

Age	Acuity
3 months	Eyes converge, baby reaches
12 months	~20/200
Younger than 4 years	20/40
4 years and older	20/30

Any difference in visual acuity between the eyes (e.g., 20/20 on the left and 20/30 on the right) is abnormal by age 5 years (Figs. 25-62 and 25-63).



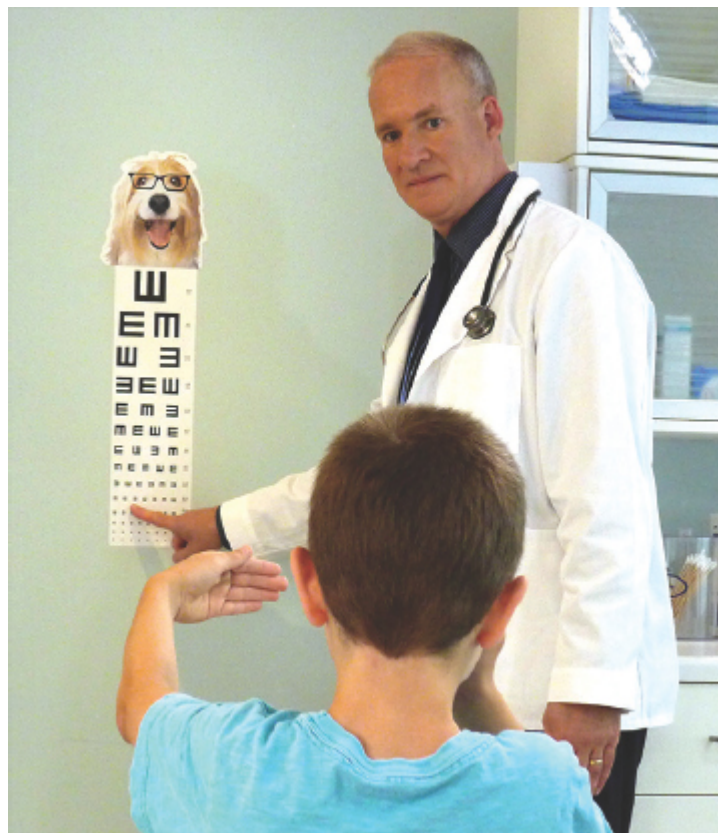

FIGURE 25-62. Testing visual acuity with a simple chart.



FIGURE 25-63. Test each eye and note the difference in acuity.

Some children develop *abnormalities in near vision*, which can lead to reading difficulties, headaches, and school problems, as well as double vision.

Visual acuity in children 4 years and older can usually be formally tested using an eye chart with one of a variety of optotypes (characters or symbols).⁴⁷ A child who does not know letters or numbers reliably can be tested using pictures, symbols, or the “E” chart. Using the “E” chart, most children will cooperate by telling you in which direction the “E” is pointing.

The most common visual disorder of childhood is *myopia*, which can be easily detected using this examination technique.

Visual Fields.

While it is often challenging, the *visual fields* can be examined in infants and young children with the child sitting on the parent’s lap. One eye should be tested at a time with the other eye covered. Hold the child’s head in the

midline while bringing an object such as a toy into the field of vision from behind the child. The overall method is the same as that for adults, except that you will have to make this into a game for your patient.

Ears

Examining the *ear canal* and *tympanic membrane* can be difficult in young children who are sensitive and fearful because they cannot observe the procedure. With a little practice though, you can master this technique. Unfortunately, *many young children need to be briefly restrained during this examination, which is why you may want to leave it for the end.*

Ask the parent for a preference regarding the positioning of the child for the examination. There are two common positions: the child lying down and restrained, and if the child is not too fearful, you may examine the ears with the child sitting on a parent's lap.

If the child is held supine, have the parent hold the arms either extended ([Figs. 25-64](#) and [25-65](#)) or close to the sides to limit motion. Hold the head and pull the pinna (auricle) upward with one hand while you hold the otoscope with your other hand.



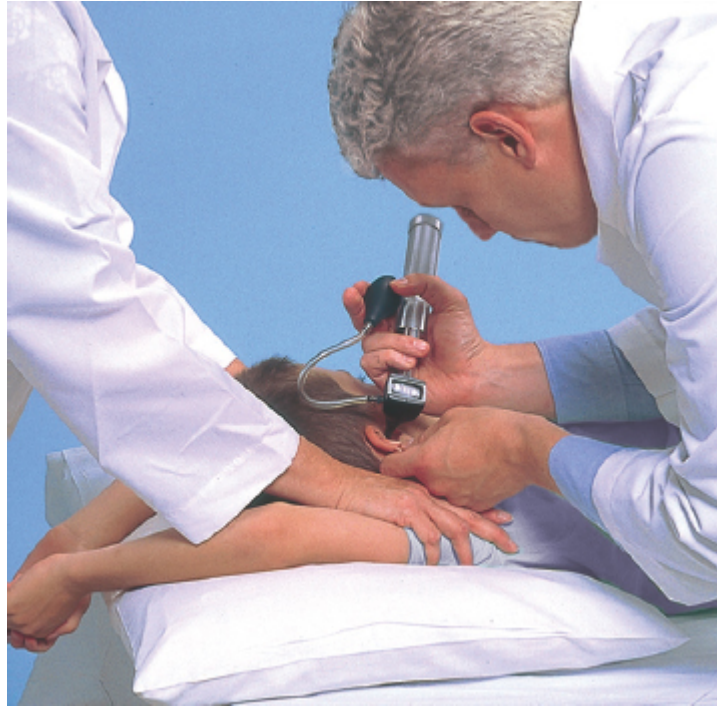

FIGURE 25-64. Gently holding the child's arms reduces reactions to the otoscope.



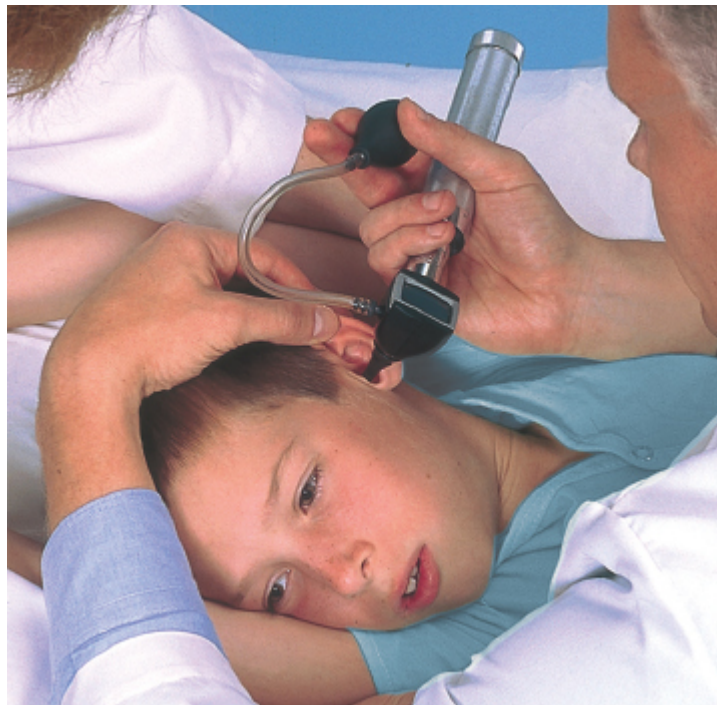

FIGURE 25-65. Hand positions for standard otoscope approach.

With otitis externa (but not otitis media), movement of the pinna elicits pain.

If the child is on the parent's lap, the child's legs should be between the parent's legs. The parent could help by placing one arm around the child's body and using the second arm to steady the head (with the parent's hand on the child's forehead).

Otoscopic Examination.

Make a game out of the otoscopic examination, such as finding an imaginary object in the child's ear or talking playfully to allay fears (Box 25-36). It may help to place the otoscopic speculum gently into the external auditory canal of one ear and then withdraw it so that the child gets used to the procedure before the actual examination. It is also helpful to show the child that the speculum does not hurt by letting the child touch it and shine a light through your finger.

Box 25-36. Tips for Conducting the Otoscopic Examination

- Use the best angle of the otoscope.
- Use the largest possible speculum.
 - A larger speculum allows you to better visualize the tympanic membrane and is less painful since it is not inserted as far as a smaller speculum.
 - A small speculum may not provide a seal for pneumatic otoscopy.
- If using a pneumatic otoscope, do not apply too much pressure or the child may cry.
- Insert the speculum $\frac{1}{4}$ – $\frac{1}{2}$ in into the canal.
- First find the landmarks.
 - Careful—sometimes the ear canal resembles the tympanic membrane.
- Note whether the tympanic membrane is abnormal.
- Remove cerumen if it is blocking your view, using one of the following:
 - Flushing of ears
 - Special plastic curettes
 - Moistened microtipped cotton swab if not totally occluded
 - Special instruments that can also be purchased.

Gently move and pull on the *pinna* before or during your otoscopic examination. Carefully inspect the area behind the pinna, over the mastoid bone. Many offices now use a tympanometer, which measures the compliance of the tympanic membrane and helps to diagnose a middle ear effusion.

With acute mastoiditis, the auricle may protrude forward and outward, and the area over the mastoid bone is red, swollen, and tender.

Many students have difficulty visualizing a child's tympanic membrane. In young children, the external auditory canal is directed upward and backward from the outside, and *the auricle must be pulled upward, outward, and backward to afford the best view*. Press the child's head with one hand, and with that same hand pull up on the auricle. Position the otoscope with your other hand.

There are two ways to hold the otoscope:

The first is the method generally used in adults, with the otoscope handle pointing upward or laterally while you pull up on the auricle. While holding the otoscope with the handle pointing down, pull up on the auricle. Steady your hand against the child's head and pull up on the auricle with that hand, while you hold the otoscope with the other hand (see Figs. 25-64 and 25-65).

The second method, with the handle of the otoscope pointing down toward the child's feet, is preferred by many pediatricians because of the angle of the auditory canal in children (Figs. 25-66 and 25-67).



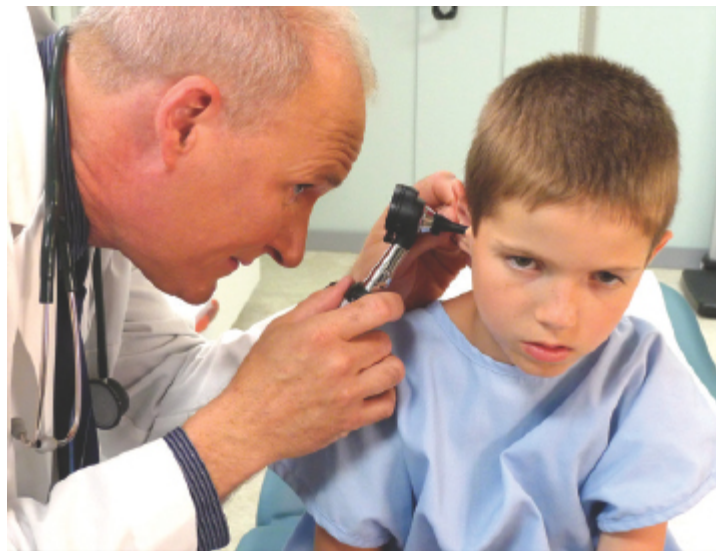

FIGURE 25-66. Gently pulling up on the auricle gives a better otoscope view with many children.



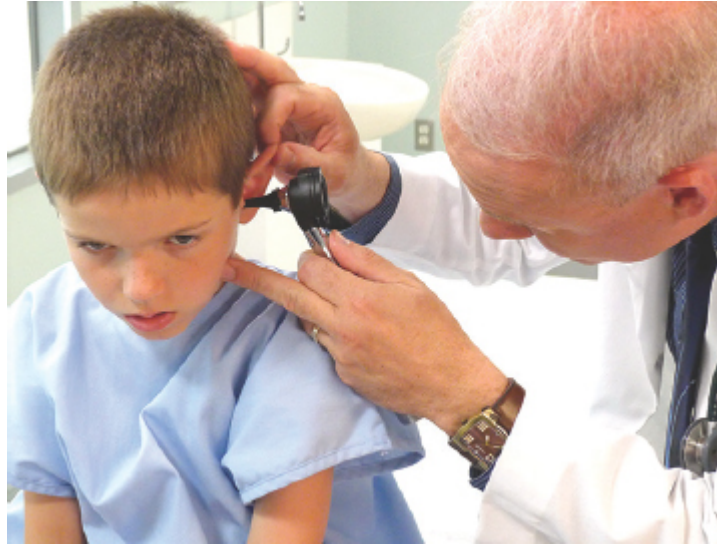

FIGURE 25-67. Auricle pulled up, handle pointed down, assessing left ear.

Acute otitis media is a common condition of childhood. A symptomatic child typically has a red, bulging tympanic membrane with a dull or absent light reflex and diminished movement on pneumatic otoscopy. Purulent material may also be seen behind the tympanic membrane. See [Table 25-7](#), Abnormalities of the Eyes, Ears, and Mouth, p. 1069. The most useful symptom in making the diagnosis is ear pain, if combined with the above signs.^{48–50}

Pneumatic Otoscopy.

You can use a *pneumatic otoscope* to improve the accuracy of diagnosis of otitis media in children ([Fig. 25-68](#)). This allows you to assess the mobility of the tympanic membrane as you increase and decrease the pressure in the external auditory canal by squeezing the rubber bulb of the pneumatic otoscope.

Sometimes acute otitis media causes a ruptured tympanic membrane, leading to pus in the auditory canal. In these cases, you will generally not visualize the tympanic membrane.

First, check the pneumatic otoscope for leaks by placing your finger over the tip of the speculum and squeezing the bulb. Note the pressure on the bulb. Then insert the speculum, obtaining a proper seal; this is critical because

failure to obtain a seal can produce a false-positive finding (lack of movement of the tympanic membrane). Of note, this process requires a patient who is not moving.

When air is introduced into the normal ear canal, the tympanic membrane and its light reflex move inward. When air is removed, the tympanic membrane moves outward. This rapid, subtle to-and-fro movement of the tympanic membrane has been likened to the luffing of a sail.



FIGURE 25-68. Pneumatic otoscope.

Significantly, *temporary hearing loss* for several months can accompany otitis media with effusion.

Movement of the tympanic membrane is absent in middle ear effusion (otitis media with effusion).

If the tympanic membrane fails to move perceptibly as you introduce positive or negative pressure, the child is likely to have a middle ear effusion (or the technique was poor).

A child with acute otitis media may flinch because of pain due to the air pressure.

Hearing Testing.

You can grossly test for hearing in very young children by using the whispered voice test. Stand behind the child (so that the child cannot read your lips), cover one of the child's ear canals, and rub the tragus, using a circular motion. Whisper letters, numbers, or a word and have the child repeat it, and then test the other ear. This technique can have similar sensitivity and specificity compared to formal testing,⁵¹ but this technique is highly variable depending on the examiner.

Younger children who fail these screening maneuvers or who have speech delay should have audiometric testing. These children may have *hearing deficits* or central auditory processing disorders.

Up to 15% of school-aged children have at least *mild hearing loss*, emphasizing the importance of screening for hearing prior to school age.⁵¹

The types of hearing loss seen in children are *conductive*, *sensorineural*, and *mixed conductive/sensorineural* hearing loss.

Causes of *conductive hearing loss* include congenital abnormalities, ossicular abnormalities, cerumen impaction, trauma, otitis media, and tympanic membrane perforation.

Formal hearing testing is necessary for accurate detection of hearing deficits in young children, and nowadays children as young as 6 months old may undergo behavioral hearing tests. Once the child is old enough to cooperate, use a formal hearing test method (Box 25-37).

Causes of sensorineural hearing loss include genetic, hereditary congenital infections, ototoxic drugs, trauma, and some infections such as meningitis.

Box 25-37. Hearing Ranges on Formal Acoustic Screening Tests	
Normal hearing	0–20 dB
Mild hearing loss	21–40 dB
Moderate hearing loss	41–60 dB
Severe hearing loss	61–90 dB
Profound hearing loss	>90 dB

The AAP recommends that *all children older than 4 years have a full-scale acoustic screening test using standardized equipment* (Figs. 25-69 and 25-70).¹⁹ Even though a normal hearing screen at birth is reassuring, some hearing loss can be acquired as children age and hearing loss can dramatically affect a child’s language and development. If you do use an acoustic screening test, be sure to test the entire acoustic range, including the speaking range (500 to 8,000 Hz). Box 25-37 shows one classification of hearing ranges.



FIGURE 25-69. Standardized testing equipment provides more precise metrics.



FIGURE 25-70. Children often enjoy a full-scale acoustic screening test.

Nose and Sinuses

Inspect the anterior portion of the nose by using a large speculum on your otoscope. Inspect the nasal mucous membranes, noting their color and condition. Look for nasal septal deviation and the presence of polyps (Fig. 25-71).

Pale, boggy nasal mucous membranes are found in children with allergic rhinitis.

Purulent rhinitis is common in viral infections.

Sinuses develop at varying ages (Box 25-38).⁵² The sinuses of older children can be palpated or percussed as in adults, looking for tenderness.⁵³ Transillumination of the paranasal sinuses of younger children has poor sensitivity and specificity for diagnosing sinusitis or fluid in the sinuses.



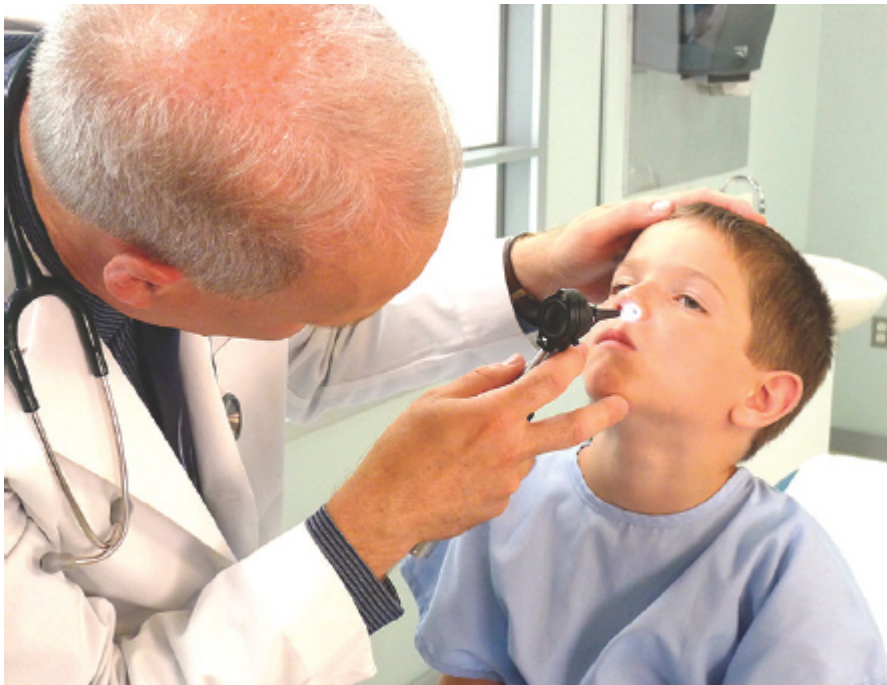

FIGURE 25-71. Nasal inspection of children.

Foul-smelling, purulent, unilateral discharge from the nose may be due to a foreign body. Young preschool children tend to stick objects into body orifices.

Nasal polyps are gray/yellow-colored growths inside the nares.

Children with (1) purulent rhinorrhea for more than 10 days, (2) worsening course, or (3) severe symptoms, high fever, and purulent rhinorrhea >3 days may have *sinusitis*. These children also have headache and sore throat, and you might note tenderness over the sinuses on percussion or palpation.⁵⁴

Box 25-38. Age of Pneumatization of Sinuses in Children

Sinus	Age of Pneumatization
Ethmoid	Birth
Maxillary	Birth to several years
Sphenoid	5–6 years
Frontal	7–8 years (continues until adolescence)

Mouth and Pharynx

For anxious or young children, it is wise to leave the examination of the mouth and pharynx until near the end because it may require parental restraint. It is often practical to examine the ears, and then the mouth. The young, cooperative child may be more comfortable sitting in the parent's lap. Healthy children are more likely to cooperate with this examination than sick children, especially if the sick child sees the tongue depressor or has had previous experience with throat cultures.

Figure 25-72 demonstrates how to get children to open their mouths. The child who can say “ahhh” will usually offer a sufficient (albeit brief) view of the posterior pharynx so that a tongue depressor is unnecessary (Box 25-39).



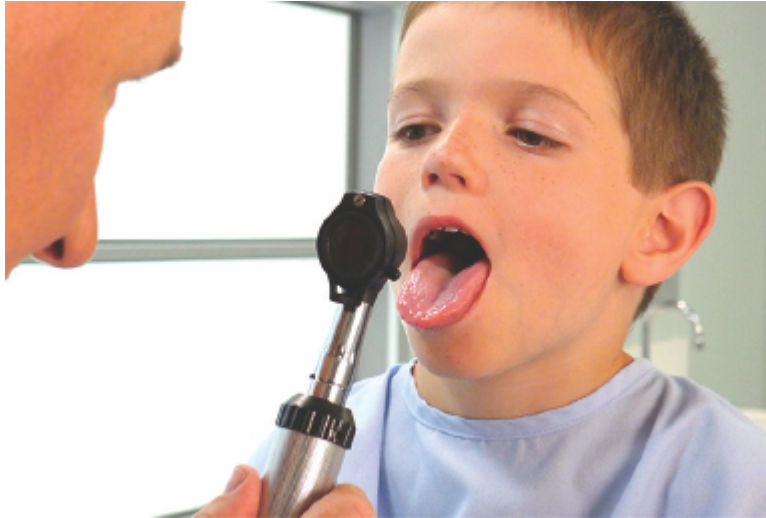

FIGURE 25-72. Children generally imitate well enough to allow you to inspect the back of their mouths.

Box 25-39. How to Get Children to Open Their Mouths (a.k.a., “Would You Please Say ‘Ahhh’?”)

- Turn it into a game.
 - *“Now let’s see what’s in your mouth.”*
 - *“Can you stick out your whole tongue?”*
 - *“I bet you can’t open your mouth really wide!”*
 - *“Let me see the inside of your teeth.”*
 - *“Can you pant like a dog on a hot day?”*
- Don’t show a tongue depressor unless really necessary.
- Demonstrate first on an older sibling (or even the parent).
- Offer enthusiastic praise for opening their mouths a little and encourage them to open even wider.

Pharynx.

If you need to use a tongue depressor, push down and pull slightly forward toward yourself while the child says “ahhh,” being careful not to place the depressor too far posteriorly, eliciting a gag reflex. Sometimes, young and anxious children will need to be restrained and will clamp their teeth and purse their lips. In these cases, carefully slip the tongue depressor between the teeth and the cheek in the vertical plane to the back of the gum line. Then turn the tongue depressor horizontally toward the tongue and push down. These techniques will either allow you to push down on the tongue or elicit a

gag reflex, which should permit a brief look at the posterior pharynx and tonsils. Careful planning and parental help are needed.

Teeth.

Examine the *teeth* for the timing and sequence of eruption, number, character, condition, and position. Abnormalities of the enamel may reflect local or general disease.

Dental caries are the most common health problem in children. They are particularly prevalent in populations living in impoverished areas and can cause both short-term and long-term problems.⁵⁵ Caries are highly preventable and can be treated with dental visits.

Carefully inspect the upper teeth as shown in [Figure 25-73](#). This is a common location for *early childhood caries*. [The technique shown in Figure 25-73 is called “lift the lip,” and it can help visualize dental caries.](#)

Visualize the inside of the upper teeth by having the child look up at the ceiling with the mouth wide open.



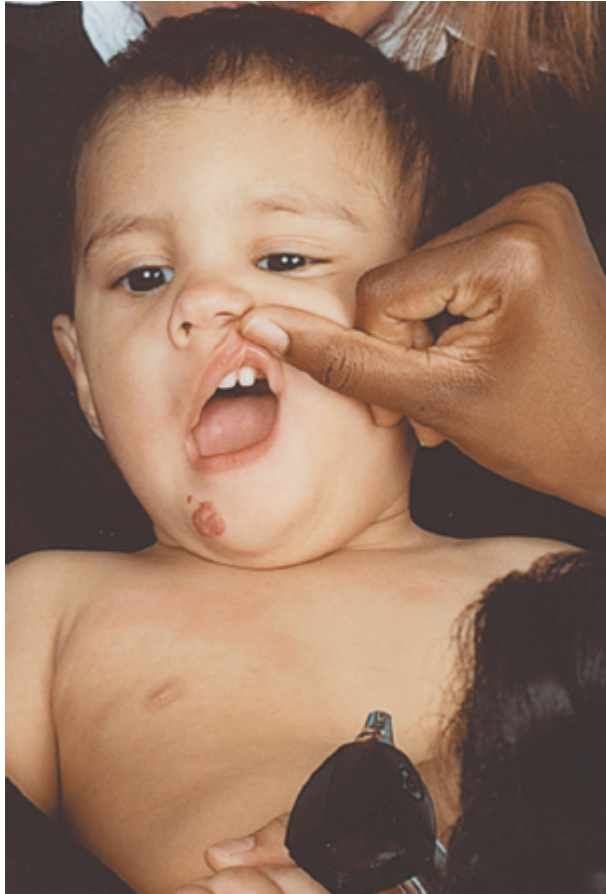

FIGURE 25-73. Lift the lip to check for dental caries.

Dental caries are caused by bacterial activity. Caries are more likely among young children who have prolonged bottle-feeding (“nursing-bottle caries”).

See [Table 25-9](#), Abnormalities of the Teeth, Pharynx, and Neck, p. 1071, for different stages of caries.

Box [25-40](#) displays the common pattern of tooth eruption. In general, lower teeth erupt a bit earlier than upper teeth.

Staining of the teeth may be intrinsic or extrinsic. Intrinsic stains may be from tetracycline use before 8 years (yellow, gray, or brown stain). Other examples of intrinsic stains that we see are the “green stain” in teeth of children with liver disease, and fluorosis (white stain) caused by the excess of ingested fluoride during early childhood. Iron preparation (black stain) and fluoride

(white stain) is an example of extrinsic stain. Extrinsic stains can be polished off; intrinsic stains cannot (see Table 25-9, Abnormalities of the Teeth, Pharynx, and Neck, p. 1071).

Box 25-40. Tooth Types and Age of Eruption

Approximate Age of Eruption ⁴⁷		
Tooth Type	Primary (months)	Permanent (years)
Central incisor	5–8	6–8
Lateral incisor	5–11	7–9
Cuspids	24–30	11–12
First bicuspid	—	10–12
Second bicuspid	—	10–12
First molars	16–20	6–7
Second molars	24–30	11–13
Third molars	—	17–22

Delayed tooth eruption can be due to a variety of conditions such as *genetic disorders involving an altered craniofacial complex, or systemic diseases*.

Look for abnormalities of the position of the teeth. These include malocclusion, maxillary protrusion (*overbite*), and mandibular protrusion (*underbite*). You can demonstrate the latter two by asking the child to bite down hard while either you or the child parts the lips. Normally, the lower teeth are contained within the arch formed by the upper teeth.

Malocclusion and misalignment of teeth can be from thumb sucking, excess pacifier use, a hereditary condition, or premature loss of primary teeth.

Tongue.

Carefully inspect the *tongue*, including the underside (Fig. 25-74). Most children will happily stick their tongue out at you and move it from side to side.



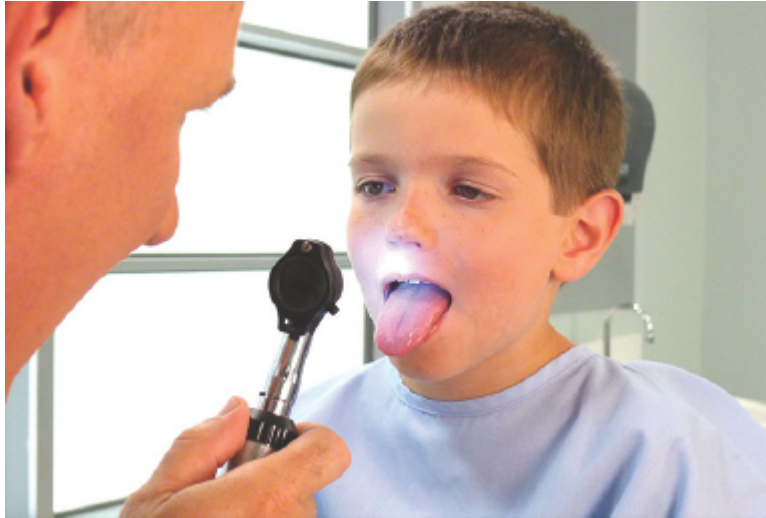

FIGURE 25-74. Inspect all parts of the tongue.

A *geographic tongue* is a benign but chronic condition in which a portion of the tongue has a rough, unusual appearance (looking like a map). The abnormal-appearing portion can vary over time and is thought to be a benign inflammatory process. Some children with geographic tongue also have fissured tongue, which is usually benign, and notable for small fissures.⁵⁶

Common abnormalities include *coated tongue* in viral infections, and *strawberry tongue*, from strep (see below) or scarlet fever.

Some young children have a tight frenulum. Have the child touch the tongue to the roof of the mouth to diagnose this condition which often does not require treatment unless it interferes with eating or speech.

Children who are severely “tongue-tied” might have a speech impediment.

Tonsils.

Note the size, position, symmetry, and appearance of the *tonsils*. The peak growth of tonsillar tissue is between 2 and 10 years (see Fig. 25-57, p. 1004). The size of the tonsils varies considerably in children and is often categorized by the percent of the width of the posterior oropharynx (e.g., reduce the opening by <25% of opening, by 50%, etc.). The tonsils in children often appear more obstructive than they really are.

Streptococcal pharyngitis typically produces white or yellow exudates on the tonsils or posterior pharynx, a beefy-red uvula, and palatal petechiae; see [Table 25-9](#), Abnormalities of the Teeth, Pharynx, and Neck, p. 1071.⁵⁷

Tonsils in children usually have deep crypts on their surfaces, which often have white concretions or food particles protruding from their depths. This does not indicate disease.

A *peritonsillar abscess* is suggested by erythema and asymmetric protrusion of one tonsil, pain, difficulty opening the mouth (trismus), and lateral displacement of the uvula.

Look for clues of a submucosal cleft palate such as notching of the posterior margin of the hard palate or a bifid *uvula*. Because the mucosa is intact, the underlying defect is easily missed, but needs referral to otolaryngology.

Extremely rarely, you may encounter a child who has a sore throat and has difficulty swallowing saliva and who is sitting up stiffly in a “tripod” position because of throat obstruction. Do not open this child’s mouth because he may have acute epiglottitis, or obstruction from another cause, and examination of the throat may induce gagging and laryngeal obstruction.

Acute epiglottitis is now rare in the United States because of immunization against *Haemophilus influenzae* type B.

Bacterial tracheitis can cause airway obstruction.

Note the quality of the child’s voice. Certain abnormalities can change the pitch and quality of the voice ([Box 25-41](#)).

Tonsillitis can be caused by bacteria, such as *Streptococcus* or *Staphylococcus*, or viruses. The “hot potato” voice is accompanied by enlarged tonsils with exudates.

Box 25-41. Voice Changes—Clues to Underlying Abnormalities

Voice Change	Possible Abnormality
Hypernasal speech	Submucosal cleft palate

Nasal voice plus snoring	Adenoidal hypertrophy
Hoarseness plus cough	Viral infection (croup)
“Hot potato speech”	Tonsillitis

The epidemic of childhood obesity has resulted in many children who snore and have *obstructive sleep apnea*.

You may note an abnormal breath odor which may help lead to a specific diagnosis.

Halitosis (bad breath) in a child can be caused by upper respiratory, pharyngeal, or mouth infection, foreign body in the nose, sinusitis, dental disease, and gastroesophageal reflux.

Neck.

Beyond infancy, the techniques for examining the neck are the same as for adults. Lymphadenopathy is unusual during infancy but very common during childhood. The child’s lymphatic system reaches its zenith of growth at 12 years, and cervical or tonsillar lymph nodes reach their peak size between 8 and 16 years (see [Fig. 25-57](#)).

Lymphadenopathy is usually from viral or bacterial infections (see [Table 25-9](#), Abnormalities of the Teeth, Pharynx, and Neck, p. 1071).

The vast majority of enlarged lymph nodes in children are due to infections (mostly viral, but sometimes bacterial) and not due to malignant disease, even though the latter is a concern for many parents. It is important to differentiate normal lymph nodes from abnormal ones or from congenital cysts of the neck.

Malignancy is more likely if the node is *>2 cm, is hard, or is fixed to the skin or underlying tissues* (i.e., not mobile) and is *accompanied by serious systemic signs* such as weight loss.

[Figure 25-27](#) on p. 993 demonstrates the typical anatomical locations of lymph nodes and congenital cysts of the neck.

Check for *neck mobility*. It is important to ensure that the neck of all children is supple and easily mobile in all directions. This is particularly important when the patient is holding the head in an asymmetric manner and when central nervous system disease such as meningitis is suspected.

In young children, it may be difficult to differentiate low posterior cervical lymph nodes from *supraclavicular lymph nodes (which are always abnormal and raise suspicion for an abdominal malignancy)*.

In children, the presence of *nuchal rigidity* is a more reliable indicator of meningeal irritation than *Brudzinski sign* or *Kernig sign*. To detect nuchal rigidity in older children, ask the child to sit with legs extended on the examining table. Normally, children should be able to sit upright and touch their chins to their chests. Younger children can be persuaded to flex their necks by having them follow a small toy or light beam. You also can test for nuchal rigidity with the child lying on the examining table, as shown in [Figure 25-75](#). Nearly all children with nuchal rigidity will be extremely sick, irritable, and difficult to examine. In many countries the incidence of bacterial meningitis has plummeted because of vaccinations.

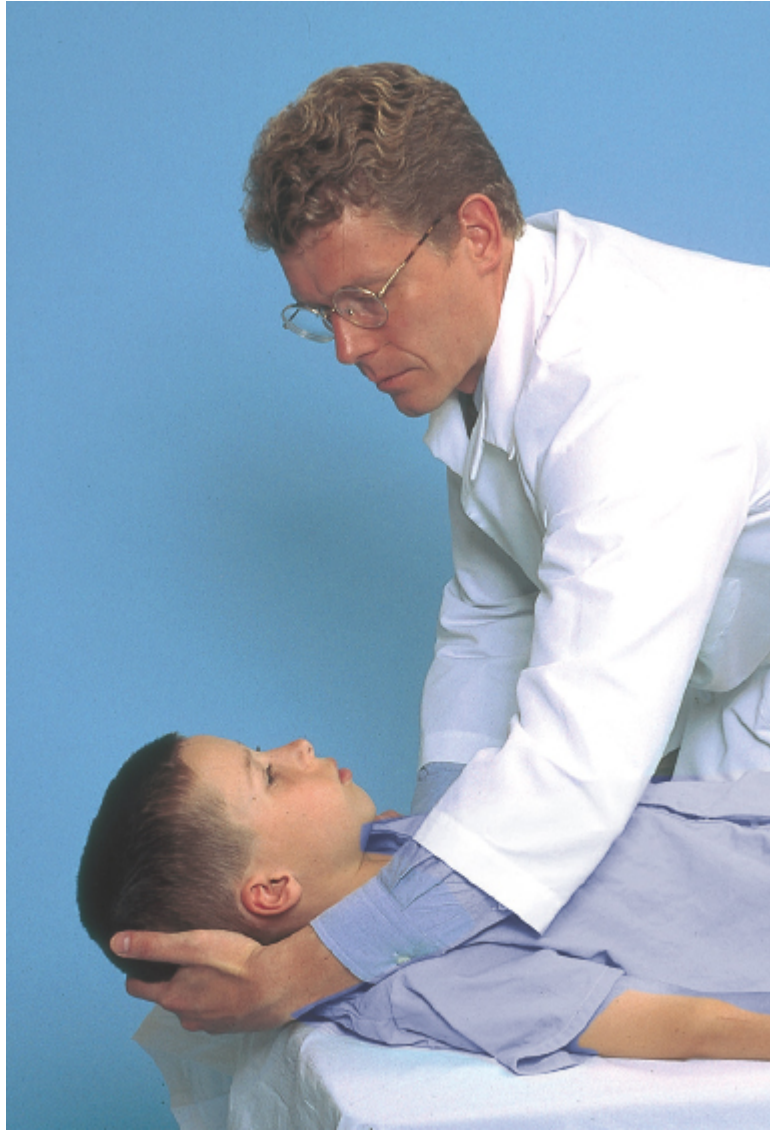

FIGURE 25-75. Inspect the neck for nuchal rigidity.

Nuchal rigidity is marked resistance to movement of the head in any direction. It suggests meningeal irritation due to meningitis, bleeding, tumor, or other causes. These children are extremely irritable and difficult to console and may have “*paradoxical irritability*”—increased irritability when being held.

When meningeal irritation is present, the child may assume the *tripod position* and is unable to assume a full upright position to perform the chin-to-chest maneuver.

See Table 25-15, Power of Prevention: Vaccine-Preventable Diseases, pp. 1078–1079.

Thorax and Lungs

As children age, the lung examination becomes similar to that for adults. Cooperation is critical.

Auscultation is usually easiest when a child barely notices (as when in a parent's lap). Let a toddler who seems fearful of the stethoscope play with it before it touches the child's chest.

With upper airway obstruction such as croup, inspiration is prolonged and accompanied by other signs such as stridor, cough, or rhonchi.

Assess the relative proportion of time spent on inspiration versus expiration. *The normal ratio is about 1:2.* Prolonged inspirations or expirations are a clue to disease location. Degree of prolongation and effort or “work of breathing” are related to disease severity.

With lower airway obstruction such as asthma, expiration is prolonged and often accompanied by wheezing (as well as coughing).

Young children asked to “*take deep breaths*” often hold their breath, further complicating auscultation. It is easier to let preschoolers breathe normally. Demonstrate to older children how to take nice, quiet, deep breaths. Make it a game. To accomplish a forced expiratory maneuver, ask the child to blow out candles on an imaginary birthday cake or use pinwheels (Fig. 25-76).



FIGURE 25-76. Getting a child to perform a forced expiration.

Pneumonia in young children is generally manifested by fever, tachypnea, dyspnea, and increased work of breathing.

Upper respiratory infections due to viruses in young children present with the same signs as in adults; children generally appear well without lower respiratory signs.

Older children will usually be cooperative for the respiratory examination and can even go through the maneuvers of assessing fremitus or listening to “E to A” changes (see p. 1019). As children grow, the evaluation by observation discussed on the previous page, such as assessing the work of breathing, nasal flaring, and grunting, becomes less helpful in assessing for respiratory pathology. Palpation, percussion, and auscultation achieve greater importance in a careful examination of the thorax and lungs.

Childhood asthma is an extremely common condition throughout the world. Children with acute asthma present with varying severity and often have increased work of breathing. Expiratory wheezing and a prolonged expiratory phase, caused by reversible bronchospasm, may be heard without the stethoscope and are apparent on auscultation. Wheezes are often

accompanied by inspiratory rhonchi caused by upper respiratory congestion.⁵⁸ Asthma flares often occur with viral infections.

Children in respiratory distress may assume a “*tripod position*” in which they lean forward to optimize airway patency (Fig. 25-77). This same position can also be caused by pharyngeal obstruction (see p. 1047).

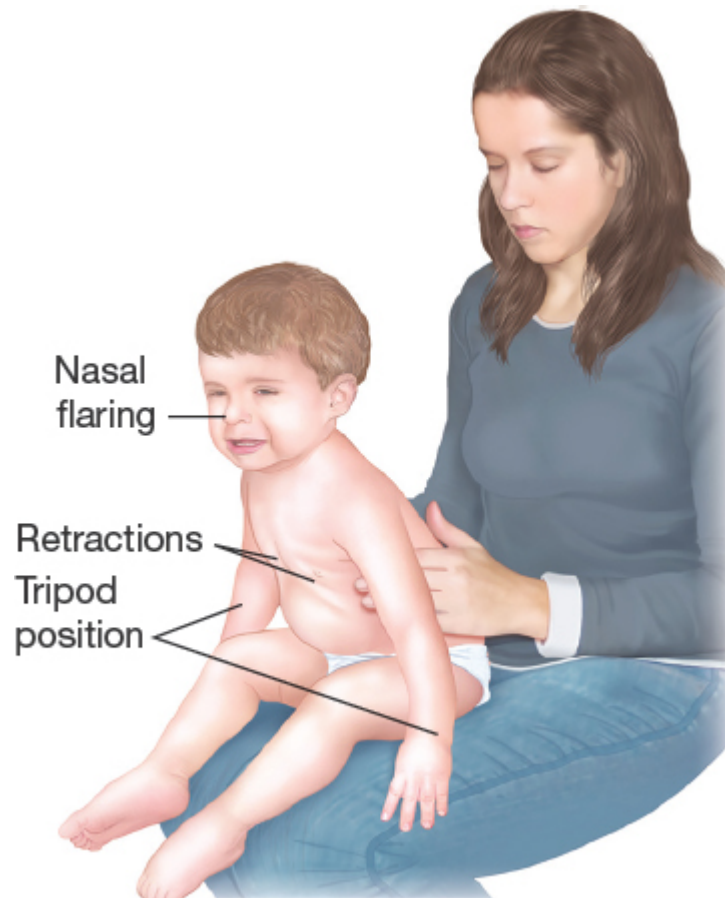

FIGURE 25-77. A child in respiratory distress.

Children exhibiting these signs of respiratory distress must be managed emergently. Possible causes include upper airway obstruction (such as epiglottitis or bacterial tracheitis), bacterial or viral lower respiratory infections, and foreign-body obstruction.

Heart

The examination of the heart and vascular systems in infants and children is similar to that in adults. However, a child's fearfulness or inability to cooperate may make the examination difficult while the desire to play will make the examination easier and more productive (Fig. 25-78). Use your knowledge of the developmental stage of each child, and some helpful techniques (Box 25-42).



FIGURE 25-78. Young children are easiest to examine when held by a parent. You can even sneak your stethoscope around to the anterior chest.

General abnormalities detected on examination may suggest increased likelihood of congenital cardiac disease as exemplified by Down syndrome or Turner syndrome.

Box 25-42. Techniques to Enhance Your Cardiac Examination in Young Children

- Young children (2–4 years)
 - Examine the child's arm or parent's arm first with your stethoscope
 - Have the child touch your stethoscope and play with it a bit

- Examine the child while he/she is on their parent's lap, and have the parent turn them to face you
- Give the child something to hold in each hand making it more challenging for the child to push you away
- Have the child watch a video on a smartphone or tablet (with the volume on low)
- Use endless chatter to hold the child's attention, pausing briefly to listen (they may forget you are listening)
- Older children (5–10 years)
 - Explain what you plan to do
 - Remind the child that the stethoscope might be cold
 - Say “*shhh*” very gently with a smile, asking the child to be quiet
 - Ask the child to just breathe normally

Benign Murmurs.

Preschool and school-aged children often have benign murmurs (Box 25-43).

The most common (*Still's murmur*) is a grade I–II/VI, musical, vibratory, early and midsystolic murmur with multiple overtones located over the mid or lower left sternal border; it may also be heard over the carotid arteries. Carotid artery compression will usually cause the precordial murmur to disappear. This murmur may be extremely variable and may be accentuated when cardiac output is increased, as occurs with fever or exercise. The murmur will diminish as the child goes from supine to sitting to standing, conversely it will often sound louder as the child lies down if you started the examination while the child was sitting.³⁸

See Box 25-43, Location and Characteristics of Benign Heart Murmurs in Children, p. 1022.

Box 25-43. Location and Characteristics of Benign Heart Murmurs in Children



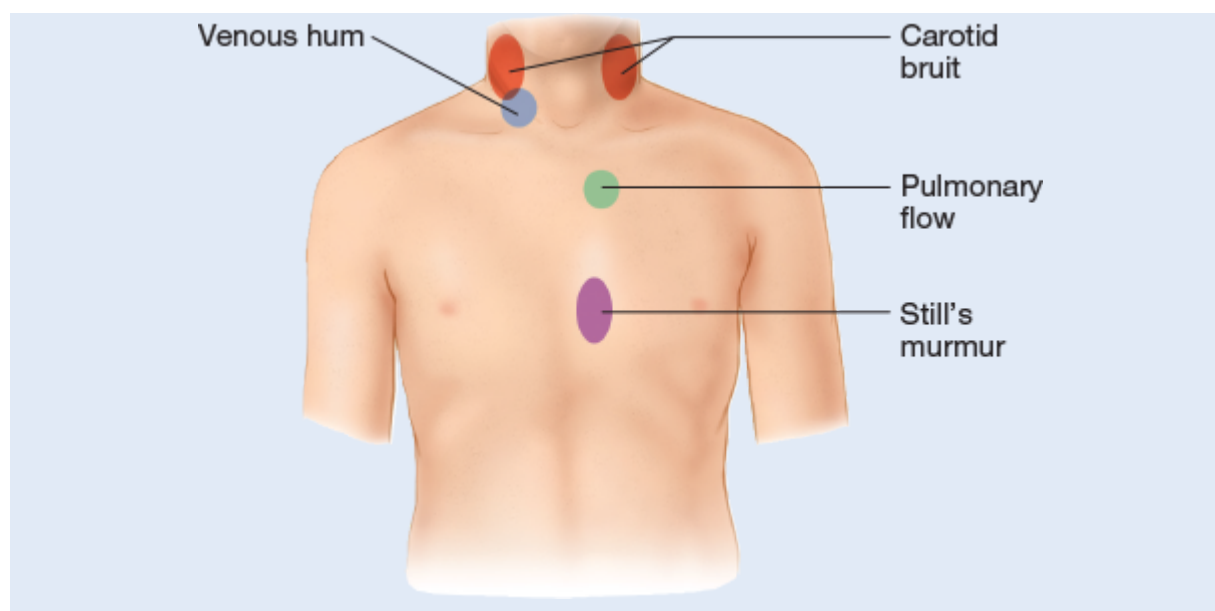

Typical Age	Name	Characteristics	Description and Location
Preschool or early school age	<i>Still's murmur</i>		Grade I–II/VI, musical, vibratory Multiple overtones Early and midsystolic Mid/lower left sternal border Frequently also a carotid bruit
Preschool or early school age	<i>Venous hum</i>		Soft, hollow, continuous Louder in diastole Just above or below the clavicle Can be eliminated by maneuvers
Preschool and later	<i>Carotid bruit</i>		Early and midsystolic Usually louder on left Eliminated by carotid compression
Preschool and school age	<i>Pulmonary flow murmur</i>		Grade 2–3 systolic crescendo–decrescendo Loudest at pulmonary auscultation area Harsh, nonvibratory Intensity increases when in the supine position

In preschool or school-aged children, you may detect a *venous hum*. This is a soft, hollow, continuous sound, louder in diastole, heard just above or below the clavicle (Fig. 25-79). It can be completely eliminated by maneuvers that

affect venous return, such as lying supine, changing head position, or jugular venous compression. It has the same quality as breath sounds and is therefore frequently overlooked.³⁸



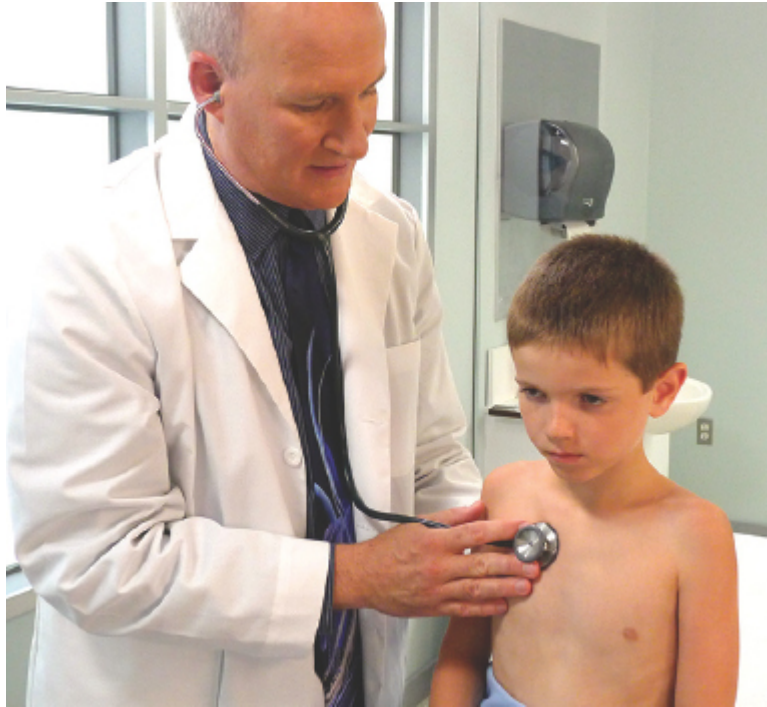

FIGURE 25-79. Listening for venous hum.

Among young children, murmurs without the recognizable features of the common benign murmurs may signify underlying heart disease and should be evaluated thoroughly by a pediatric cardiologist.

Pathologic murmurs that signify cardiac disease can first appear after infancy and during childhood. Examples include *aortic stenosis* and *mitral valve disease*.

The murmur heard in the carotid area or just above the clavicles is known as a *carotid bruit*. It is early and midsystolic with a slightly harsh quality. It is usually louder on the left and may be heard alone or in combination with the Still's murmur. It may be completely eradicated by carotid artery compression (Fig. 25-80).

A *pulmonary flow murmur* is typically located in the left upper sternal border. It is a grade I–II/VI, soft systolic crescendo–decrescendo murmur. The second heart sound is normal (i.e., not unusually loud). Like the Still's murmur, it also is louder when the child lies down. It is quieter when the patient sits or stands or holds his/her breath.



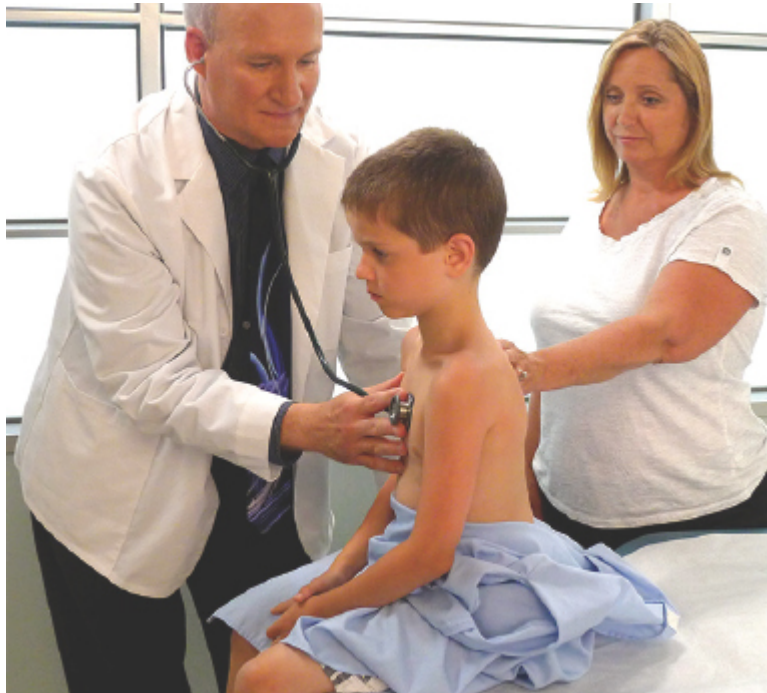

FIGURE 25-80. Carotid artery compression while listening to murmur.

Blood Pressure in Extremities.

Measure the blood pressure in both arms and one leg one time to check for possible *coarctation of the aorta*. Thereafter, only the right arm blood pressure needs to be measured after a coarctation has been ruled out.

In coarctation of the aorta the blood pressure is lower in the legs than in the arms.

Abdomen

Toddlers and young children commonly have protuberant abdomens, most apparent when they are upright. The examination can follow the same order as for adults except that you may need to distract the child during the examination.

An exaggerated “pot-belly appearance” may indicate *malabsorption* from celiac disease, cystic fibrosis, or constipation; in developing countries it can be a sign of kwashiorkor or intestinal parasites.

Most children are ticklish when you first place your hand on their abdomens for *palpation*. This reaction tends to disappear, particularly if you distract the child with conversation and place your whole hand flush on the abdominal surface for a few moments without probing. For children who are particularly sensitive and who tighten their abdominal muscles you can start by placing the child’s hand under yours. Eventually, you will be able to remove the child’s hand and palpate the abdomen freely. Palpate the *liver* edge and measure its span as you would in an adult using percussion techniques. Expected liver spans by percussion are shown in [Box 25-44](#).

A common condition of childhood that can occasionally cause a protuberant abdomen is *constipation*. The abdomen is often tympanitic on percussion, and stool is sometimes felt on palpation.

Try flexing the knees and hips to relax the child’s abdominal wall, as shown in [Figure 25-81](#). Palpate lightly in all areas, then deeply, leaving the site of potential pathology to the end.

Chronic or recurrent abdominal pain is relatively common in children. Some functional disorders causing abdominal pain include irritable bowel syndrome, functional dyspepsia, and childhood functional abdominal pain syndrome. Other causes in children include gastritis or ulcer, gastroesophageal reflux, constipation, and inflammatory bowel disease.



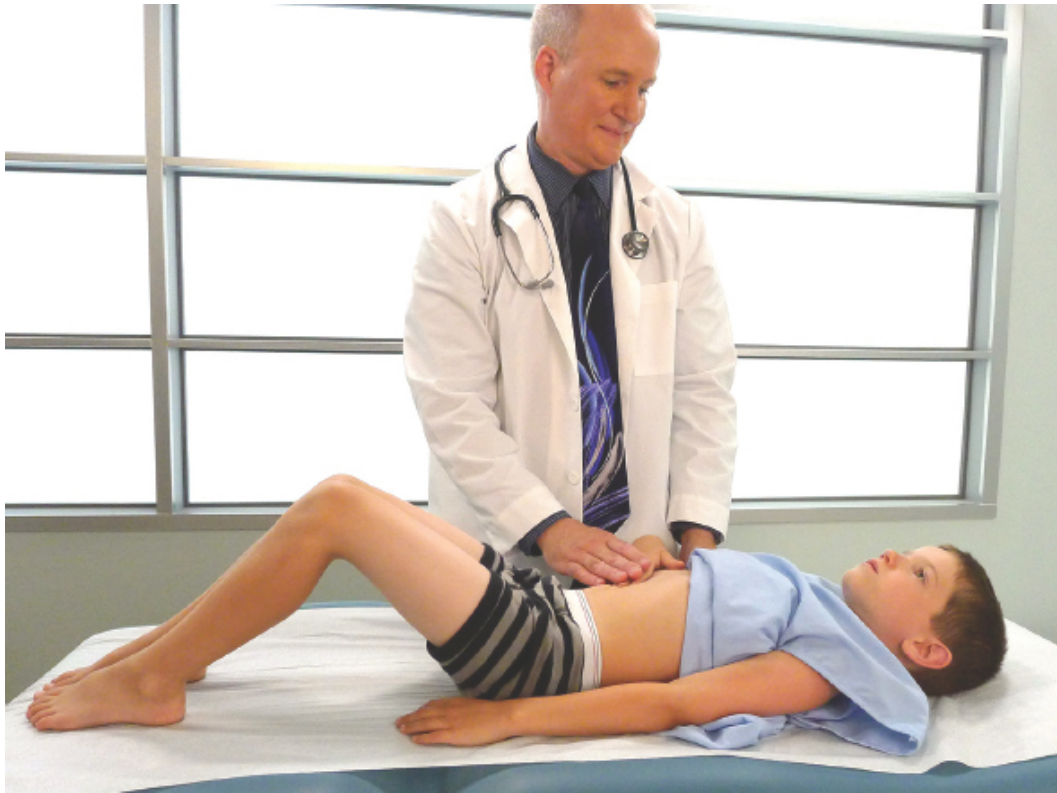

FIGURE 25-81. Position child as shown to palpate abdomen.

Many children present with abdominal pain from *acute gastroenteritis*. Despite pain, their physical examination is relatively normal except for increased bowel sounds on auscultation and mild tenderness on palpation.

The childhood obesity epidemic has resulted in many children who have extremely obese abdomens. This makes the examination more challenging but the steps for examining the abdomen are the same.

Hepatomegaly in young children is unusual. It can be caused by cystic fibrosis, parasites, fatty liver, hepatitis, and tumors.

Box 25-44. Expected Liver Span of Children by Percussion

Mean Estimated Liver Span (cm)		
Age in Years	Males	Females

2	3.5	3.6
3	4.0	4.0
4	4.4	4.3
5	4.8	4.5
6	5.1	4.8
8	5.6	5.1
10	6.1	5.4

If hepatomegaly is accompanied by splenomegaly, portal hypertension, storage diseases, chronic infections, and malignancy should be considered.

Various diseases can cause *splenomegaly*, including infections, hematologic disorders such as hemolytic anemias, infiltrative disorders, and inflammatory or autoimmune diseases, as well as congestion from portal hypertension.

The *spleen*, like the liver, may be palpable in some children. It too is soft with a sharp edge, and it projects downward like a tongue from under the left costal margin. The spleen is moveable and rarely extends more than 1 to 2 cm below the costal margin.

Palpate the *other abdominal structures*. You will commonly note pulsations in the epigastrium caused by the aorta. This is felt most easily to the left of the midline, on deep palpation.

An *abdominal mass* felt on palpation may represent stool from constipation, a distended bladder, or a serious condition such as a tumor.

Palpating for abdominal tenderness in an older child is the same as for the adult; however, the causes of abdominal pain are often different, encompassing a wide spectrum of acute and chronic diseases. Localization of tenderness may help you pinpoint the abdominal structures most likely to be causing the abdominal pain.

In a child with an *acute abdomen*, as in acute appendicitis, check for involuntary rigidity, rebound tenderness, a Rovsing sign, or a

positive psoas or obturator sign (see pp. 647–648).⁵⁹ Gastroenteritis, constipation, and gastrointestinal obstruction are other possible etiologies of acute abdominal pain.

Male Genitalia.

An appropriate chaperone such as a parent should be present during the genital examination. Inspect the penis. The size in prepubertal children has little significance unless it is abnormally large or small. In boys who are obese, the fat pad over the symphysis pubis may obscure the penis.

In *precocious puberty*, the penis and testes are enlarged with signs of pubertal changes. Other pubertal changes also occur. It is due to excess androgens and can be caused by multiple conditions including adrenal or pituitary tumors.

Examination by *palpation* of the scrotum and testes of a young boy may cause the testis to retract upward into the inguinal canal (*cremasteric reflex*) and thereby appear to be undescended. Examine the child when he is relaxed because anxiety stimulates the cremasteric reflex. Have the boy lie down, and with warm hands, *palpate the lower abdomen, working your way downward toward the scrotum along the inguinal canal. This will minimize retraction of the testes* into the canal. If you can detect the testis in the scrotum it is descended, even if it spends much time in the inguinal canal. A retractile testis can be brought into the scrotum and remains there, while an undescended testis may be able to be brought into the scrotum but readily pops up into the inguinal canal.

Cryptorchidism may be noted at this age. It requires surgical correction. It should be differentiated from a retractile testis.

A *painless scrotal mass* in a young boy is usually due to a hydrocele or a nonincarcerated inguinal hernia. Other rare causes include a varicocele or tumor.

A painful testicle requires urgent consultation and treatment.

Possible causes of a *painful testicle* include infection such as epididymitis or orchitis, torsion of the testicle, or torsion of the appendix testis.

The cremasteric reflex can be elicited by gently stroking upward or downward along the medial aspect of the thigh. The testis on the side being stroked will move upward.

Examine the inguinal canal as you would for adults noting any swelling that may reflect an inguinal hernia. If desired, have the boy increase abdominal pressure by pretending to blow a balloon or fill up his cheeks by pursing his lips and blowing; note whether a bulge in the inguinal canal increases with Valsalva.

Inguinal hernias in older boys present as they do in adult men with swelling in the inguinal canal, particularly following a Valsalva maneuver.

Female Genitalia

An appropriate chaperone such as a parent should be present during the examination. The genital examination can be anxiety provoking for the older child and for parents. Nevertheless, it is important to perform it to detect abnormalities and to reassure parents in the case of normal examination findings. Depending on the child's developmental stage, explain what parts of the body you will check and that this is part of the routine examination.

The appearance of pubic hair before age 7 years should be considered *precocious adrenarche* and requires evaluation to determine the cause.

After infancy, the labia majora and minora flatten out and the hymenal membrane becomes thin, translucent, and vascular, with the edges easily identified.

Rashes on the external genitals can be from physical irritation, sweating, and candidal or bacterial infections including streptococcal infection.

The genital examination is the same for all ages of children, from late infancy until adolescence. Use a calm, gentle approach including a developmentally appropriate explanation as you do the examination. A bright light source is essential. Most children can be examined in the supine, frog-leg position.

If the child seems reluctant, it may be helpful to have the parent sit on the examination table with the child; alternatively, the examination may be performed while the child sits in the parent's lap. Do not use stirrups as these may frighten the child. [Figure 25-82](#) demonstrates a 5-year-old girl sitting on her parent's lap with the parent holding her knees outstretched.

Examine the genitalia in an efficient and systematic manner. Inspect the external genitalia for pubic hair, the size of the clitoris, the color and size of the labia majora, and the presence of rashes, bruises, or other lesions.

FIGURE 25-82. Positioning the mother behind her child has a calming effect.

Vulvovaginal pruritis and erythema can be caused by external irritants, bubble baths, masturbatory activity, pinworms, or other infections such as *Candida* or sexually transmitted infections.

Next, visualize the structures by separating the labia with your fingers, as shown in [Figure 25-83](#). You can also grasp the labia between your thumb and index finger of each hand, separating the labia majora with gentle traction laterally and toward the examiner in order to the inner structures as shown in [Figure 25-84](#). *Labial adhesions*, or fusion of the labia minora, may be noted in prepubertal children. They are normal findings. They may be a normal variant.

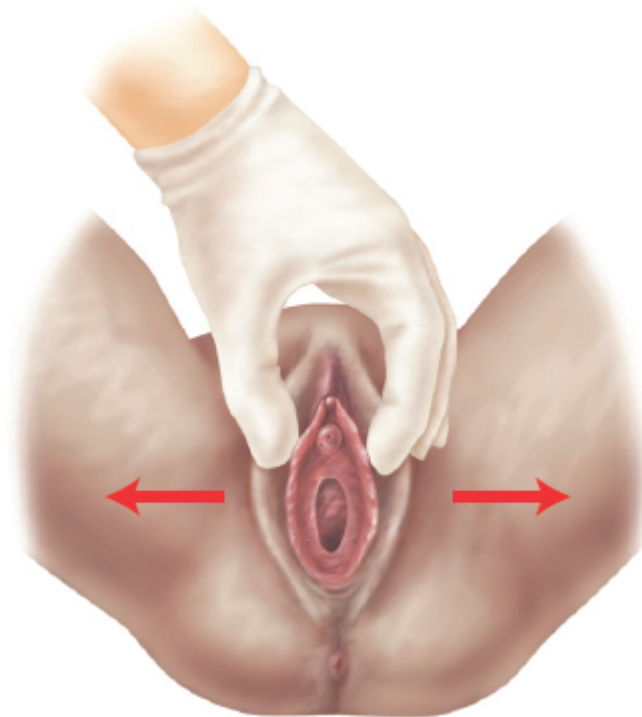

FIGURE 25-83. Separate labia to assess genital structures.

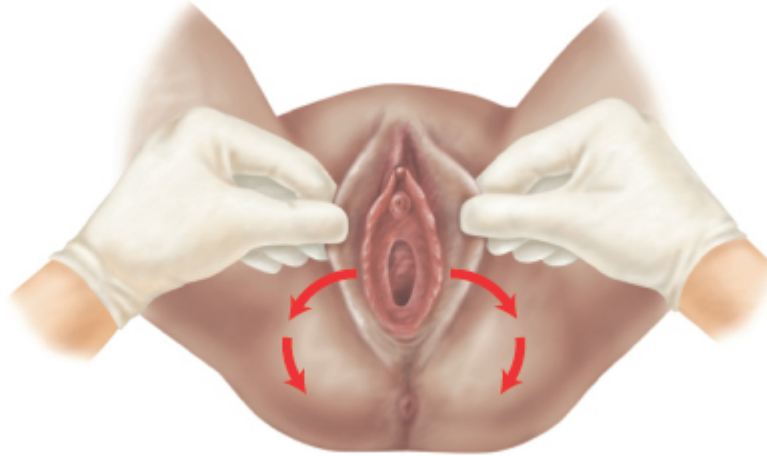

FIGURE 25-84. Using thumb and forefinger to examine inner structures.

A vaginal discharge in early childhood can be from perineal irritation (e.g., bubble baths or soaps), foreign body, nonspecific vulvovaginitis, Candida, pinworms, or a sexually transmitted infection from sexual abuse.

Precocious puberty can induce menses in a young girl.

Purulent, profuse, malodorous, and blood-tinged discharge should be evaluated for the presence of infection, foreign body, or trauma.

The finding of vaginal bleeding is worrisome and warrants further evaluation.

Note the condition of the labia minora, urethra, hymen, and proximal vagina. If you are unable to visualize the edges of the hymen, ask the child to take a deep breath to relax the abdominal muscles.

Another useful technique (to be performed only by an experienced pediatric examiner, such as during an examination for possible sexual abuse) is to position her in the knee–chest position, as shown in Figures 25-85 and 25-86. These maneuvers will often open the hymen. Experienced examiners can also use saline drops to make the edges of the hymen less sticky.

Sexual abuse is unfortunately far too common throughout the world. Up to one fifth of women report some history of sexual

abuse as a child; while many of these do not involve severe physical trauma, some do.⁶⁰

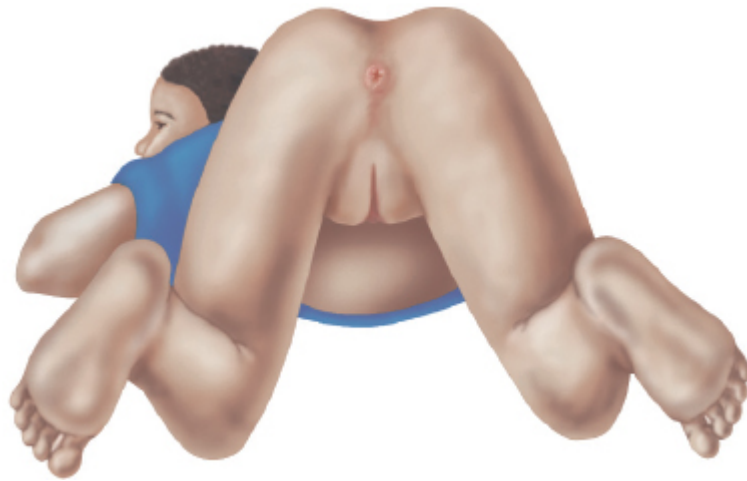

FIGURE 25-85. Position for more advanced technique to visualize hymen.

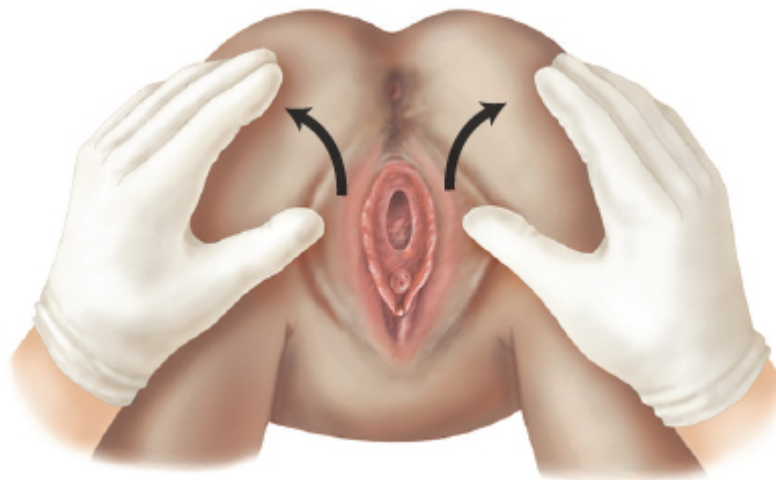

FIGURE 25-86. Using thumbs to separate labia to open the hymen.

Avoid touching the hymenal edges because the hymen is exquisitely sensitive without the protective effects of hormones. Examine for discharge, labial adhesions, lesions, estrogenization (indicating onset of puberty), hymenal variations (such as imperforate or septate hymen, which are rare), and hygiene. A thin, white discharge (leukorrhea) can be present. A speculum examination of the vagina and cervix is contraindicated in a prepubertal child unless there is suspicion of severe trauma or foreign body; it should be performed by an expert.

Abrasions or signs of trauma of the external genitalia can be from benign causes such as masturbation, irritants, or accidental trauma, but should also raise the possibility of sexual abuse. See [Table 25-12, Physical Signs of Sexual Abuse](#), p. 1076.

The normal hymen in infants and young girls can have various configurations, as shown in [Box 25-45](#). The physical examination may reveal mounds, notches, and tags on the hymen which may all be normal variants. The size of the vaginal orifice can vary with age and with examination technique. Therefore, there is no correlation between the size of the vaginal orifice and whether or not the patient has been sexually assaulted.

Box 25-45. Normal Configurations of the Hymen in Prepubertal and Adolescent Females



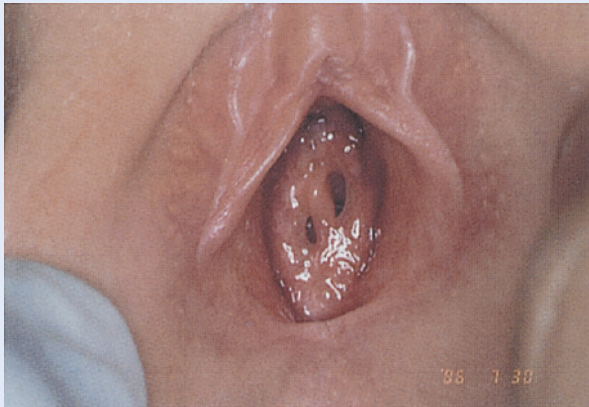

6-year-old girl with a septate hymen causing two orifices. Traction is needed to visualize the two openings.



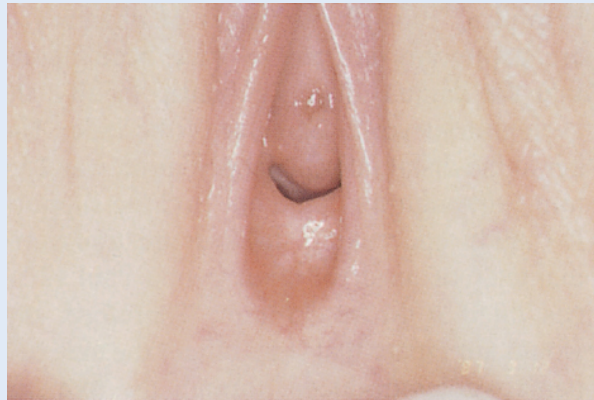

7-year-old girl with a crescent-shaped hymen. Crescentic hymens do not encircle the vaginal orifice but rather border the lower part of the vaginal orifice and extend to the posterior and lateral margins of the hymenal ring.



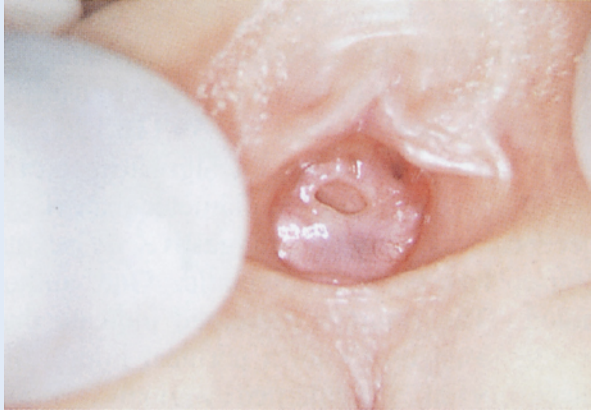

2-year-old girl with an annular hymen, visible with labial traction. Annular means that the hymen surrounds the orifice circumferentially.



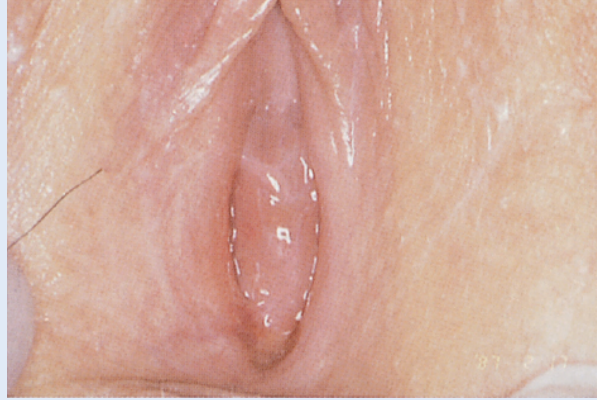

9-year-old girl with redundant labial tissue suggesting estrogen effect. Greater traction or a knee—chest position would reveal a normal orifice. If unable to locate an orifice, consider the possibility of an imperforate hymen.



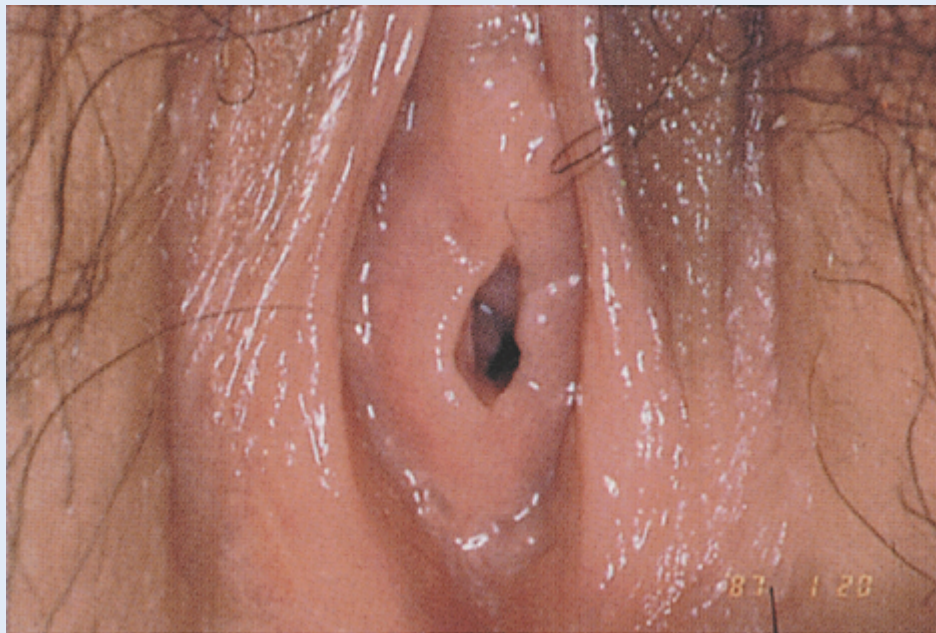

12-year-old girl with annular hymen and hormonal influence of puberty, causing thickened, pink tissue.

Source of photos: Reece R, Ludwig S, eds. *Child Abuse: Medical Diagnosis and Management*. 2nd ed. Lippincott Williams & Wilkins; 2001.

The physical examination may reveal signs that suggest *sexual abuse*, and the examination is particularly important if there are suspicious clues in the history.

As demonstrated in Table 25-12, Physical Signs of Sexual Abuse, p. 1076, physical signs strongly suggestive of *sexual abuse* include lacerations, ecchymoses and newly healed scars of the hymen, lack of hymenal tissue from 3 to 9 o'clock while the patient is in the supine position, and healed hymenal transections. Other signs such as purulent discharge and herpetic lesions are concerning as well.

Even with known abuse, the majority of examinations will be unremarkable; a normal genital examination does not rule out sexual abuse.

If the hymenal edges are smooth and without interruption in the inferior half, the hymen is probably normal (but does not rule out abuse since the hymen, like most other tissues, can heal over 7 to 10 days). Certain physical findings, however, suggest the possibility of sexual abuse and require more complete evaluation by an expert in the field.

Rectum and Anus

The rectal examination is not routine but should be done whenever intra-abdominal, pelvic, or perirectal disease is suspected. The examination of the young child can be performed with the child in either the side-lying or lithotomy position. For many young children, the lithotomy position is less threatening and easier to perform. Have the child lie on the back with the knees and hips flexed and the legs abducted. Drape the child from the waist down. Provide frequent reassurance during the examination and ask the child to breathe in and out through the mouth to relax. Spread the buttocks and observe the anus. You can use your lubricated gloved index finger, even in small children. Palpate the abdomen with your other hand, both to distract the child and to note the abdominal structures between your hands. The prostate gland is not palpable in young boys.

Anal skin tags are present in inflammatory bowel disease but are more often an incidental finding when located in the midline.

Tenderness noted on rectal examination of a child usually indicates an infectious or inflammatory cause, such as an *abscess or appendicitis*.

Reflex anal dilatation suggests the possibility of sexual abuse involving the rectum and requires more complete examination by an expert.

Musculoskeletal System

In older children, abnormalities of the upper extremities are rare in the absence of injury.

Toddlers may acquire *nursemaid's elbow* or subluxation of the radial head from a tugging injury. They will hold their arms slightly flexed at the elbows.

The normal young child has increased lumbar concavity and decreased thoracic convexity compared with the adult, and often has a protuberant abdomen.

Observe the child standing and walking barefoot. Ask the child to touch the toes, rise from sitting, run a short distance, and pick up objects. You will detect most abnormalities by watching carefully from both front and behind.

The cause of acute limp in childhood is usually trauma or injury, although many etiologies are possible including infection of the bone, joint, or muscle and also malignancy. In an obese child, consider *slipped capital femoral epiphysis*.

During early infancy, there is a common and normal progression from bowleggedness (Fig. 25-87) that begins to disappear at about 18 months of age, often followed by transition toward knock-knees.

The *knock-knee pattern* (Fig. 25-88) is usually maximal by age 3 years and gradually corrects by age 7 years.



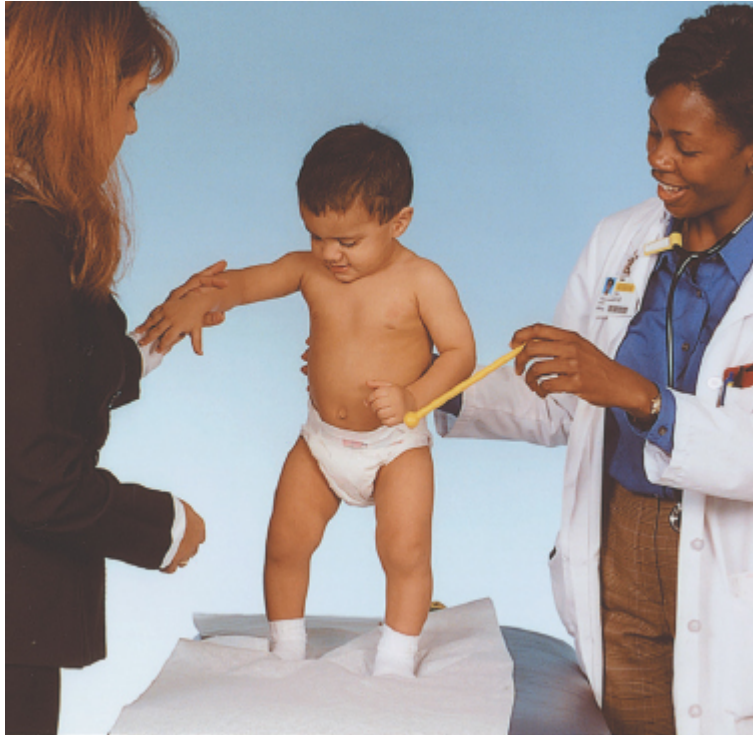

FIGURE 25-87. Bowleggedness is normal in early childhood.



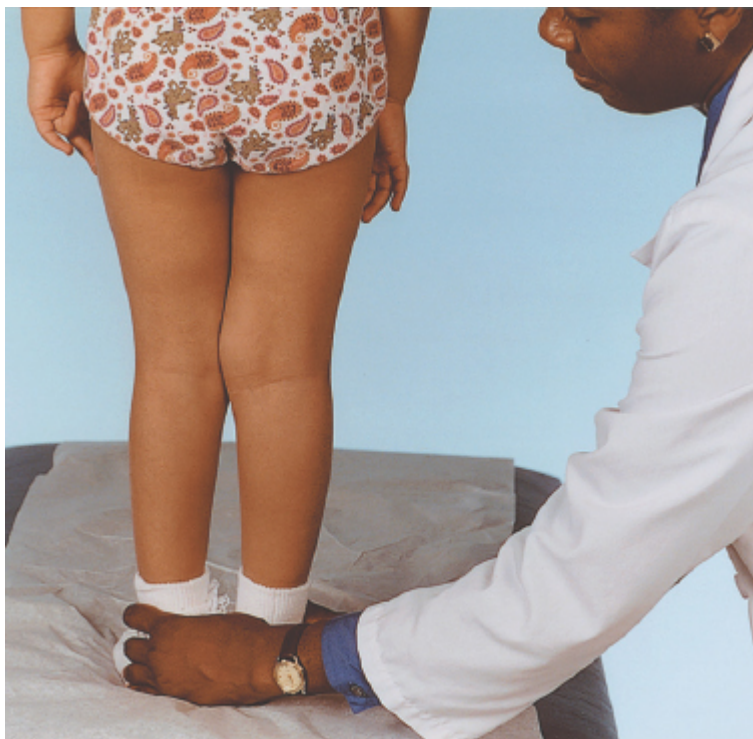

FIGURE 25-88. Knock-knee is not unusual in childhood.

Severe bowing of the legs (*genu varum*) may still be physiologic bowing that will spontaneously resolve. Extreme bowing or unilateral bowing may be from pathologic causes such as *rickets* or *tibia vara (Blount disease)*.

The presence of tibial torsion can be assessed in several ways⁴³; one method is shown in [Figure 25-89](#). Have the toddler lie prone on the examination table, with the knees flexed to 90 degrees. Note the thigh-foot axis. Usually there is 0 to 10 degrees of internal or external rotation noted by a foot pointing off in a direction. A negative thigh-foot angle indicates tibial torsion. Check the position of the malleoli—they should be symmetric.

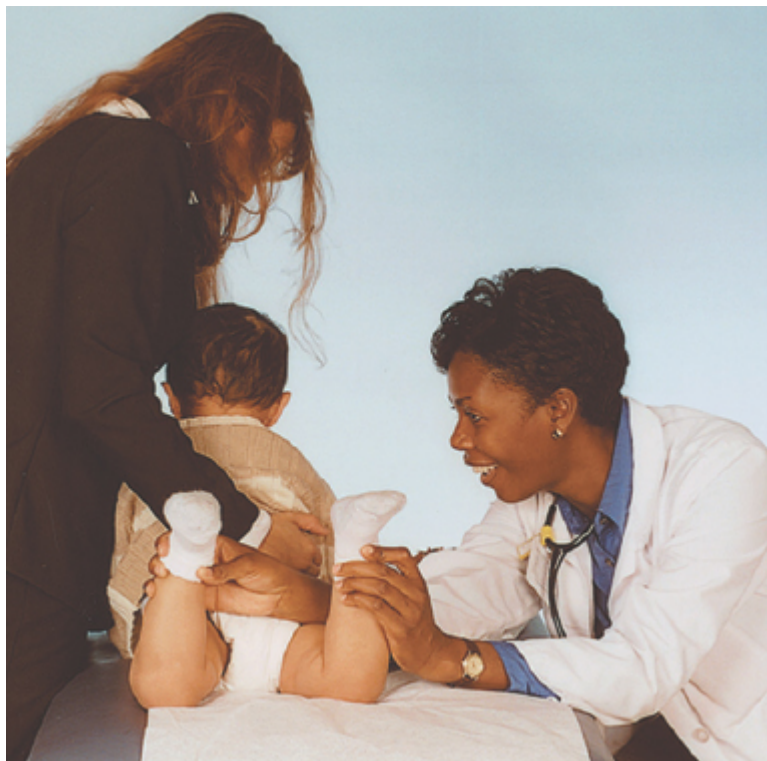

FIGURE 25-89. Checking for tibial torsion.

The most common lower extremity pathology in childhood is injury from accidents. Fractures are somewhat common in young children due to incompletely developed bones and growth plates and frequent injuries during play. Joint injuries, sprains, and strains are common in young children.

A chronic limp in childhood could be caused by *Blount disease*, *hip disorders* such as avascular necrosis of the hip, leg-length discrepancy, spinal disorder, or rarely a malignancy.

Medial femoral torsion (or femoral anteversion) is an inward twisting of the femur resulting in toeing in by the child after age 3 to 4 years; this tends to resolve by 8 to 10 years of age although many adults have some toeing in as well.

Inspect any child who can stand for *scoliosis* using techniques described on page 1055.

Determine any *leg shortening* that may accompany hip disease by comparing the distance from the anterior superior spine of the ilium to the medial malleolus on each side. Make sure the hips are level. Straighten the child by pulling gently on the legs, and then compare the levels of the medial malleoli with each other. Put a small ink dot over the prominent malleoli and touch them together for a direct measure.

Have the child stand straight and place your hands horizontally over the iliac crests from behind. Small discrepancies can be noted. If such a discrepancy is noted and you suspect leg-length discrepancy, with one iliac crest higher than the other, place a book under the shorter leg—if this equalizes the iliac crests then a leg-length discrepancy is likely.

Test for severe hip disease with its associated weakness of the gluteus medius muscle. Observe from behind as the child shifts weight from one leg to the other (Figs. 25-90 and 25-91). A pelvis that remains level when weight is shifted from one foot to the other is a *negative Trendelenburg sign*.⁶¹ With an abnormal positive sign in severe hip disease, the *pelvis tilts toward the unaffected hip* (the hip muscle does not hold the hip level resulting in a drop in the nonweight-bearing leg) during weightbearing on the affected side (*positive Trendelenburg sign*).



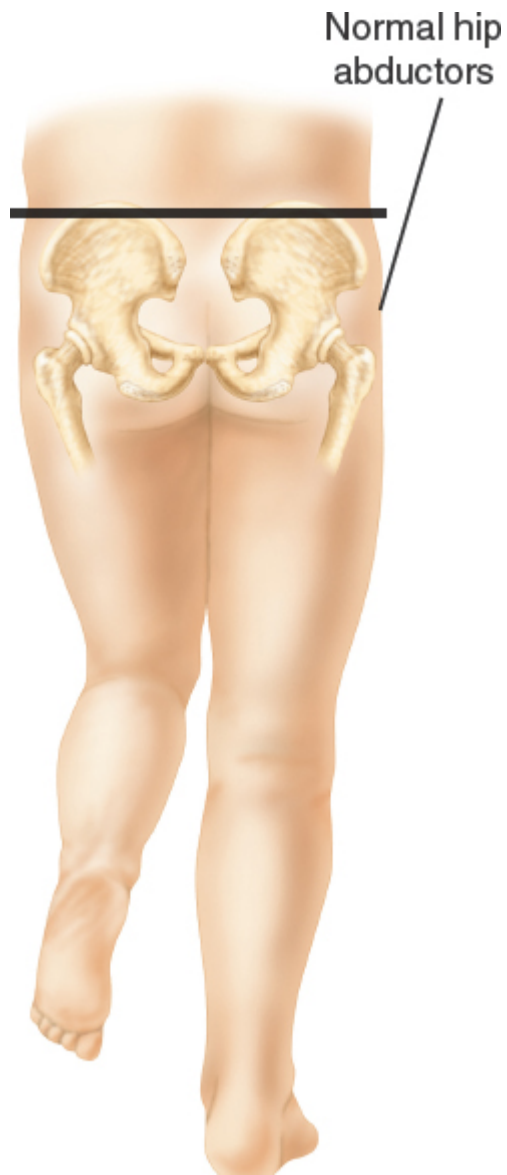

FIGURE 25-90. Negative Trendelenburg sign.



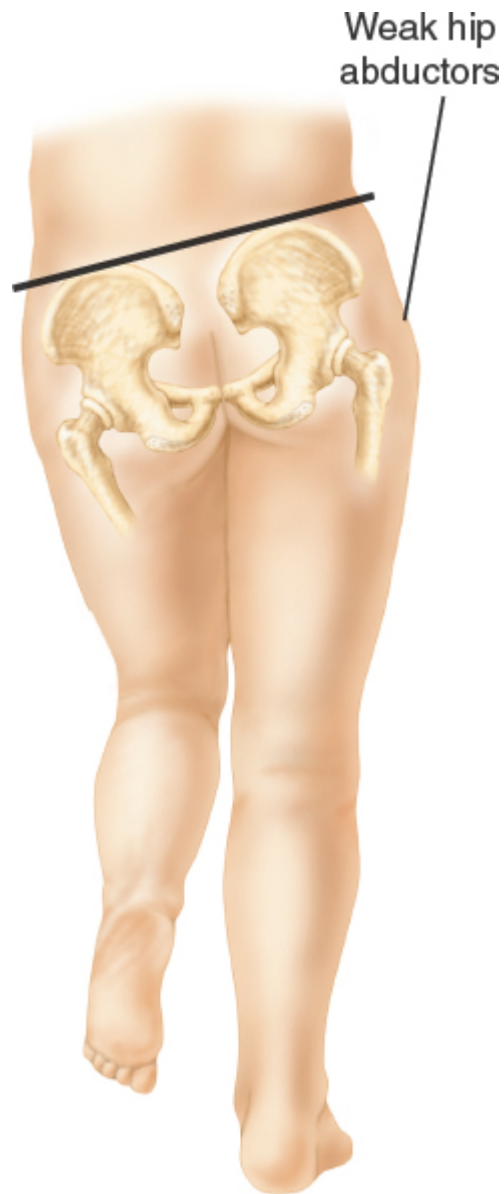

FIGURE 25-91. Positive Trendelenburg sign.

Nervous System

Beyond infancy, the neurologic examination includes the components evaluated in adults. Combine the neurologic and developmental assessment; turn this into a game with the child to assess optimal development and neurologic performance.

Children with *spastic diplegias* will often have hypotonia as infants and then excessive tone with spasticity, scissoring, and

perhaps clenched fists as toddlers and young children.

Use a validated developmental screen for preschool children. Children usually enjoy this component, and you can too. Many neurologic conditions in children are accompanied by developmental abnormalities. You can ask children older than 3 years to draw a picture or copy objects and then discuss their pictures to test simultaneously for fine motor coordination, cognition, and language.

Problems with social interaction, verbal and nonverbal communication, restricted interests, and repetitive behaviors could be signs of *autism*.

Distinguish between isolated delays in one aspect of development (e.g., coordination or language) and more generalized delays several components. The latter is more likely to reflect global neurologic disorders such as *cognitive disability* that can have many etiologies.

Sensation.

The sensory examination can be performed by using a cotton ball or tickling the child. This is best performed with the child's eyes closed. Do not use pin pricks.

Gait, Strength, and Coordination.

Observe the child's gait while the child is walking and, optimally, running. Note any asymmetries, weakness, undue tripping, or clumsiness.

Follow developmental milestones to test for appropriate maneuvers such as heel-to-toe walking (Fig. 25-92), hopping, and jumping. Use a toy to test for coordination and strength of the upper extremities.

In children with uncoordinated gait, be sure to distinguish orthopedic causes such as positional deformities of the hip, knee, or foot from neurologic abnormalities such as *cerebral palsy, ataxia, or neuromuscular conditions*.

If you are concerned about the child's strength, have the child lie on the floor and then stand up, and closely observe the stages. Most normal children will

first sit up, then flex the knees, and extend the arms to the side to push off from the floor and stand up.

Hand preference is often demonstrated by age 2 years, although many preschool children use one hand or another preferentially for different tasks. If a younger child has clear hand preference, check for weakness in the nonpreferred upper extremity.



FIGURE 25-92. Heel-to-toe walking is a coordination milestone.

In certain forms of *muscular dystrophy* with weakness of the pelvic girdle muscles, children will rise to standing by rolling over prone and pushing off the floor with the arms while the legs remain extended (*Gower sign*).

Deep Tendon Reflexes.

Deep tendon reflexes can be tested as in adults. First, demonstrate the use of the reflex hammer on the child's hand, assuring the child that it will not hurt.

Children love to feel their legs bounce when you test their patellar reflexes. Have the child keep the eyes closed during some of this examination because tensing will disrupt the results.

Children with *meningitis, encephalitis, or cerebral abscess* can have abnormalities of cranial nerves, although they also have altered consciousness and other signs.

Cerebellar Function.

The cerebellar examination can be tested using finger-to-nose and rapid alternating movements of the hands or fingers (Figs. 25-93 and 25-94). Children older than 5 years should be able to tell right from left so you can assign them right–left discrimination tasks as is done in the adult patient.



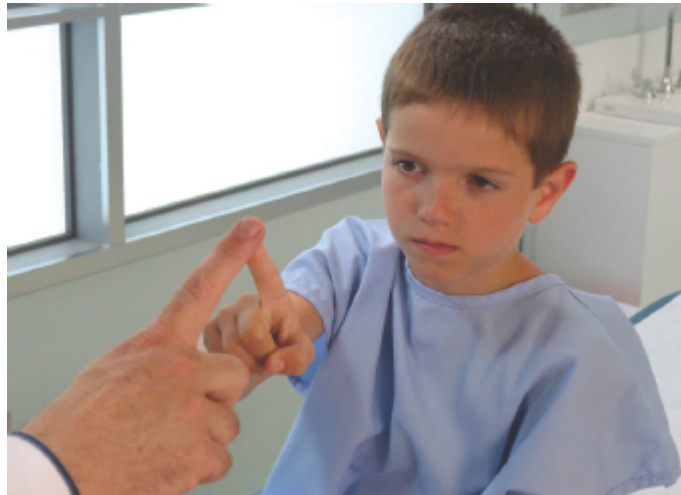

FIGURE 25-93. Finger-to-nose test—first have child touch your finger.



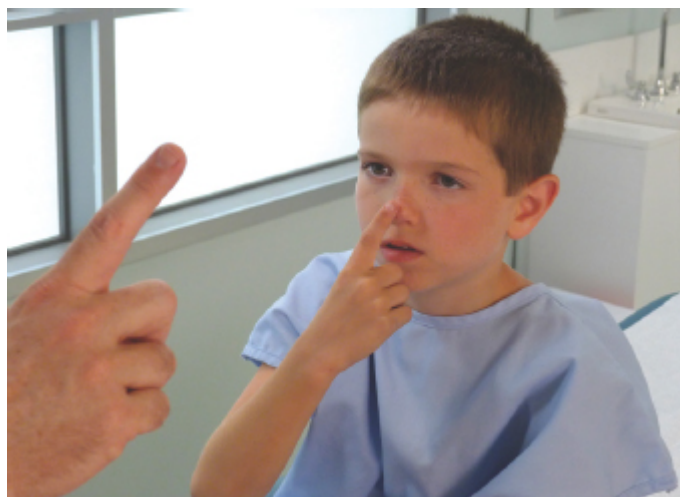

FIGURE 25-94. Then have the child touch her or his nose.

Some children with *attention deficit disorder with hyperactivity (ADHD)* will have difficulty cooperating with your neurologic and developmental examination because of problems focusing. These children often have high-energy levels, fidgetiness, and a history of difficulty in school or structured situations. Other conditions such as anxiety may have similar manifestations, so a complete history and physical examination is warranted.

Cranial Nerves.

The cranial nerves can be assessed quite well using developmentally appropriate strategies, as shown in [Box 25-46](#).

Box 25-46. Strategies to Assess Cranial Nerves in Young Children

Cranial Nerve		Strategy
I	Olfactory	Testable in older children.
II	Visual acuity	Use Snellen chart after age 3 years. Test visual fields as for an adult. A parent may need to hold the child's head.
III, IV, VI	Extraocular movements	Have the child track a light or an object (a toy is preferable). A parent may need to hold the child's head.

V	Motor	Play a game with a soft cotton ball to test sensation. Have the child clench the teeth and chew or swallow some food.
VII	Facial	Have the child “make faces” or imitate you as you make faces (including moving your eyebrows) and observe symmetry and facial movements.
VIII	Acoustic	Perform auditory testing after age 4 years. Whisper a word or command behind the child’s back and have the child repeat it.
IX, X	Swallow and gag	Have the child stick the “whole tongue out” or “say ‘ah’.” Observe movement of the uvula and soft palate. Test the gag reflex.
XI	Spinal accessory	Have the child push your hand away with his head. Have the child shrug his shoulders while you push down with your hands to “see how strong you are.”
XII	Hypoglossal	Ask the child to “stick out your tongue all the way.”

Localizing neurologic signs are rare in children but can be caused by *trauma, brain tumor, intracranial bleed, or infection*. Children with *increased intracranial pressure* can develop cranial nerve abnormalities as well as papilledema and altered mental status.

Children with *mild cerebral palsy* may have both slightly increased tone and hyperreflexia.

Although *facial nerve palsy* can be congenital, it is often caused by infection or trauma.

RECORDING YOUR FINDINGS

The format of the clinical record is the same for both children and adults. Although the sequence of the physical examination may vary, convert your clinical findings into the same order of the traditional written or electronic format.

Initially, you may use sentences to describe your findings; later you will use phrases. The style here contains phrases appropriate for most write-ups. As you read through this write-up, you will note some atypical findings. Try to test yourself. See if you can interpret these findings. You will also note the modifications necessary to accommodate reports from the small child's parent, rather than from the child.

Recording the Pediatric Examination

4/19/2020

Eli is an active, 26-month-old boy accompanied by his father, Matthew Nolan, who is concerned about his development and behavior.

Source and Reliability: Father.

Chief Complaint: Slow development and difficult behavior.

History of Present Illness: Eli appears to be developing more slowly than his older sister did. He uses only single words and simple phrases, rarely combines words, and appears frustrated with not being able to communicate. People understand less than one-quarter of his speech. Physical development seems normal to the mother: he can throw a ball, kick, scribble, and dress himself well. He has had no head trauma, chronic illnesses, seizures, or regression in his milestones.

Eli's dad is also concerned about his behavior. Eli is extremely stubborn, frequently has tantrums, gets angry easily (especially with his older sister), throws objects, bites, and physically strikes others when he doesn't get his way. His behavior seems worse around his father who reports that he is "fine" at his childcare center. He moves from one activity to another with an inability to sit still to read or play a game. Of note, he is sometimes affectionate and cuddly. He does make eye contact and plays normally with toys. He has no unusual movements.

Eli is an extremely picky eater who eats a large quantity of junk food and little else. He will not eat fruits or vegetables and drinks

enormous quantities of juice and soda. His father has tried everything to get him to eat healthy food, to no avail.

The family has been under substantial stress during the past year because Eli's father has been unemployed. Although Eli now has Medicaid insurance, the parents are uninsured.

Eli sleeps through the night.

Medications. One multivitamin daily.

Past History

Pregnancy. Uneventful. Dad reduced tobacco intake to a half-pack a day and drank alcohol at times. He denies use of other drugs or any infections.

Newborn Period. Born vaginally at 40 weeks; left the hospital in 2 days. Birth weight 2.5 kg (5 lb, 8 oz). Dad does not know why Eli was small at birth.

Illnesses. Only minor illnesses; no hospitalizations.

Accidents. Required sutures last year for a facial laceration secondary to a fall on the road. He did not lose consciousness and had no sequelae.

Preventive Care. Eli has had regular preventive check-ups. At the last appointment 6 months ago, his regular physician said that Eli was a bit behind on some developmental milestones and suggested a childcare center that she knew was excellent, as well as increased parental attention to reading, speaking, playing, and stimulation. Immunizations are up to date. His lead level was elevated mildly last year and Dad reports that he had "low blood." His physician recommended iron supplements and foods high in iron, but Eli really won't eat these foods.

Family History

Strong family history of diabetes (two grandparents, none with diabetes as children) and hypertension. No family history of childhood developmental, psychiatric, or chronic illnesses.

Developmental History: Sat up at 6 months, crawled at 9 months, and walked at 13 months. First words ("mama" and "car") said at

approximately 1 year.

Personal and Social History: Parents are married and live with the two children in a rented apartment. Dad has not had a steady job for 1 year but has worked intermittently in a gym. Mom works as a waitress part-time while Eli is in childcare.

Mom had depression during Eli's first year and attended some counseling sessions but stopped because she could not pay for them or medications. She gets support from her mother who lives 30 minutes away, and many friends, some of whom babysit occasionally.

Despite substantial family stress, Dad describes a loving and intact family. They try to eat dinner together daily, limit television, read to both children (although Eli won't sit still), and go to the nearby park regularly to play.

Environmental Exposures. Both parents smoke, although generally outside the house.

Safety. Dad reports this as a major concern: he can barely leave Eli out of his sight without him getting into something. He fears he will run under a car; the family is thinking of fencing in their small yard. Eli sits in his car seat most of the time; smoke detectors work in the home. Dad's guns are locked; medications are in a cabinet in the parents' bedroom.

Review of Systems

General. No major illnesses.

Skin. Dry and itchy. Last year he was prescribed hydrocortisone for it.

Head, Eyes, Ears, Nose, and Throat (HEENT). **Head:** No trauma. **Eyes:** Vision fine. **Ears:** Multiple infections in the past year. Frequently ignores parents' requests; they can't tell if this is purposeful or if he can't hear well. **Nose:** Often runny; Dad wonders about allergies. **Mouth:** No dentist visit yet. Brushes teeth sometimes (a frequent source of dispute).

Neck. No lumps. Glands in neck seem large.

Respiratory. Frequent cough and whistle in chest. Dad cannot identify trigger; it tends to go away. He can run around all day without seeming to get tired.

Cardiovascular. No known heart disease. He had a murmur when younger, but it went away.

Gastrointestinal. Appetite and eating habits described above. Regular bowel movements. He is in the process of toilet training and wears pull-ups at night, but not at childcare.

Urinary. Good stream. No prior urinary tract infections.

Genital. Normal.

Musculoskeletal. He is “all boy” and never gets tired. Minor bumps and bruises occasionally.

Neurologic. Walks and runs well; seems coordinated for age. No stiffness, seizures, or fainting. Dad says his memory seems great, but his attention span is poor.

Psychiatric. Generally, seems happy. Cries easily; bounces back and forth from trying to be independent to needing cuddling and comforting.

Physical Examination

General Appearance: Eli is an active and energetic toddler. He plays with the reflex hammer, pretending it is a truck. He appears closely bonded with his father, looking at him occasionally for comfort. He seems concerned that Eli will break something. His clothes are clean.

Vital Signs. Ht 90 cm (90th percentile). Wt 16 kg (>95th percentile). BMI 19.8 (>95th percentile). Head circumference 50 cm (75th percentile). BP 108/58. Heart rate 90 beats per minute and regular. Respiratory rate 30/min; varies with activity. Temperature (ear) 37.5°C. Obviously no pain.

Skin. Normal except for bruises on the anterior aspects of his legs, and patchy, dry skin over external surface of elbows.

HEENT. *Head:* Normocephalic; no lesions. *Eyes:* Difficult to examine because he won't sit still. Symmetric with normal extraocular movements. Pupils 4 to 5 mm, and symmetrically reactive to light. Discs difficult to visualize; no hemorrhages noted. *Ears:* Normal pinna; no external abnormalities. Normal external canals and tympanic membranes (TMs). *Nose:* Normal nares; septum midline. *Mouth:* Several darkened teeth (inside surface of upper incisors). One clear cavity on upper right incisor. Tongue normal. Cobblestoning of posterior pharynx; no exudates. Tonsils large but adequate gap (1.5 cm) between them. No allergic shiners.

Neck. Supple, midline trachea, no thyroid palpable.

Lymph Nodes. Easily palpable (1.5 to 2 cm), firm, mobile anterior cervical lymph nodes bilaterally. Small (0.5 cm) nodes in inguinal canal bilaterally. All lymph nodes mobile and nontender.

Lungs. Good expansion. No tachypnea or dyspnea. Congestion audible but seems to be upper airway (louder near mouth, symmetric). No rhonchi, rales, or wheezes. Clear to auscultation.

Cardiovascular. PMI in 4th or 5th interspace and midsternal line. Normal S₁ and S₂. No murmurs or abnormal heart sounds. Normal femoral pulses; dorsalis pedis pulses palpable bilaterally. Capillary refill brisk.

Breasts. Normal, with some fat under both.

Abdomen. Protuberant but soft; no masses or tenderness. Liver span 2 cm below right costal margin (RCM) and not tender. Spleen and kidneys not palpable. Bowel sounds present.

Genitalia. Tanner I circumcised penis; no pubic hair, lesions, or discharge. Testes descended, difficult to palpate because of active cremasteric reflex. Normal scrotum both sides.

Musculoskeletal. Normal range of motion of upper and lower extremities and all joints. Spine straight. Gait normal.

Neurologic. *Mental Status:* Happy, cooperative, active child. *Developmental:* Gross motor—Jumps and throws objects. Fine

motor—Imitates vertical line. Language—Does not combine words; single words only, three to four noted during examination. Personal—social—Washes face, brushes teeth, and puts on shirt. Overall—Normal, except for language, which appears delayed. *Cranial Nerves*: Intact, although several difficult to elicit. *Cerebellar*: Normal gait; good balance. *Deep tendon reflexes (DTRs)*: Normal and symmetric throughout with downgoing toes. *Sensory*: Deferred.



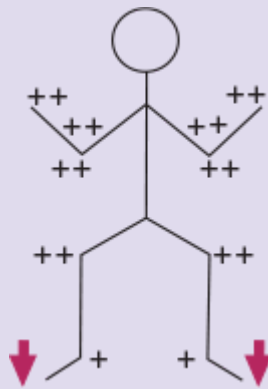

HEALTH PROMOTION AND COUNSELING: EVIDENCE AND RECOMMENDATIONS

Children 1 to 4 Years

The AAP and Bright Futures periodicity schedules for children include health supervision visits at 12, 15, 18, and 24 months followed by annual visits when the child is 3 and 4 years old.^{30,34} An additional visit at 30 months is also recommended to assess the child's development.

During these health supervision visits clinicians address concerns and questions from parents, evaluate the child's growth and development, perform a comprehensive physical examination, and provide anticipatory guidance about healthy habits and behaviors, social competence of caregivers, family relationships, and community interactions. [This is a](#)

critical age for preventing childhood obesity as *many children begin their trajectory toward obesity after the age of 2 years*.

It is also important to assess the child's development. Standardized developmental screening instruments are recommended to measure the different dimensions of a child's development (see p. 944) because clinicians often fail to identify problems in the general history and examination.⁶² Similarly, it is important to differentiate normal (but potentially challenging) childhood behavior from abnormal behavioral or mental health problems.

Box 25-47 demonstrates the major components of a health supervision visit for a 3-year-old, stressing health promotion. You do not have to wait for a health supervision visit to address many of these health promotion issues; they can be addressed during other types of visits, even when the child is mildly ill.

Box 25-47. Components of a Health Supervision Visit for a 3-Year-Old

Discussions with Parents

- Parental concerns¹⁸
- Providing advice
- Childcare, school, social
- Major topic areas: development, nutrition, safety, oral health, family relationships, community

Developmental Assessment

- Assessment of milestones: gross and fine motor, personal-social, language, and cognitive; use a validated developmental screener.

Physical Examination

- Careful examination, including growth parameters with percentiles for age.

Screening Tests

- Vision (formal testing starting at age 3 years), hearing (formal testing starting at age 4 years), hematocrit and lead (if high risk), screen for social risk factors

Immunizations

- See updated AAP schedule

Anticipatory Guidance

Healthy Habits and Behaviors

- Injury and illness prevention
Car seats, poisons, tobacco exposure, supervision

- Nutrition and exercise
Obesity assessment; healthy meals and snacks
- Oral health
Brushing teeth; dentist

Parent–Child Interaction

- Reading and fun times, child-directed play, limiting screen time

Family Relationships

- Activities, babysitters

Community Interaction

- Childcare, resources

Children 5 to 10 Years

The AAP and Bright Futures periodicity schedules for children recommend annual health supervision visits during this period.¹⁸

As for earlier ages, these visits present opportunities to assess the child's physical, mental, and developmental health and the parent–child relationship and the child's relationships with peers and school performance (Fig. 25-95).

Once again, health promotion should be incorporated into all interactions with children and families. Older children enjoy talking directly with the examiner. In addition to discussing health, safety, development, and anticipatory guidance with parents, include the child in these conversations using age-appropriate language and concepts. Discuss the child's experience and perceptions of school, interactions with peers, and other cognitive and social activities.



FIGURE 25-95. As children develop, mental health and peer relationships become increasingly important.

Focus on healthy habits such as good nutrition, exercise, reading, stimulating activities, healthy sleep hygiene, screen time, and safety. About 20% of children have some type of chronic physical, developmental, or mental condition.⁶³ These children should be seen more frequently for monitoring, disease management, and preventive care (Fig. 25-96). Some behaviors that become established at this age can lead to or exacerbate chronic conditions such as obesity or eating disorders. Health promotion is critical to optimize healthy habits and minimize unhealthy ones. Helping families and children with chronic diseases deal most effectively with these disorders is a key part of health promotion.



FIGURE 25-96. Connecting with children with chronic conditions can positively affect health outcomes.

For all children, health promotion involves assessing and promoting the family's overall health.

The specific components of the health supervision visit for older children are the same as the components for younger children. Emphasize school performance and experiences as well as appropriate and safe sports and activities and healthy peer relationships.

ADOLESCENTS: HEALTH HISTORY

The key to successfully examining adolescents is a *comfortable, confidential environment*. This makes the examination more relaxed and informative.

Consider the teen's cognitive and social development when deciding issues of privacy, parental involvement, and confidentiality (Fig. 25-97).

Adolescents usually respond positively to anyone demonstrating a genuine interest in them. Show such interest early and then sustain the connection for effective communication. Adolescents are more likely to open up when the interview focuses on them rather than on their problems.



FIGURE 25-97. Trust-building is vital with the adolescent patient.

In contrast to most other interviews, *start with specific questions* to build trust and rapport and get the conversation going. You may have to do more talking than usual at the beginning. Chat informally about friends, school, hobbies, and family. Using silence in an attempt to get adolescents to talk or asking about feelings directly is usually not a good idea.

It is particularly important to use summarization and transitional statements and to explain what you are going to do during the physical examination. The physical examination can also be an opportunity to engage young persons. *Once you have established rapport, return to more open-ended questions.* At that point, make sure to ask what concerns or questions the adolescent may have.

Because adolescents are often reluctant to ask their most important questions (which are sometimes about sensitive topics), ask if the adolescent has anything else to discuss. A useful phrase to use is “*tell me what other questions you have.*” Another technique is to use the phrase: “*other kids your age often have questions about . . .*”

Adolescents’ behavior is related to their developmental stage and not necessarily to chronologic age or physical maturation. Their appearance may fool you into assuming that they are functioning on a more future-oriented and

realistic level. This is particularly true regarding “early bloomers,” who look older than their age. The reverse can also be true, especially in teens with delayed puberty or chronic illness.

Issues of *confidentiality* are important in adolescence. Explain to both parents and adolescents that the best health care allows adolescents some degree of independence and confidentiality. It helps if the clinician starts asking the parent to leave the room for part of the interview when the child is age 11 to 12 years. This prepares both parents and teens for future visits when the patient spends time alone with the clinician.

Before the parent leaves, obtain relevant clinical history from him or her, such as certain elements of past history, and clarify the parent’s agenda for the visit. Adolescents need to know that you will hold in confidence what they discuss with you.

However, never make confidentiality unlimited. Always state explicitly that you may need to act on information that makes you concerned about safety: *“I will not tell your parents what we talk about unless you give me permission, or I am concerned about your safety. For example, if you were to talk to me about hurting yourself or someone else and I thought that you really were at risk to follow through, I would need to discuss it with others in order to help you.”* Familiarize yourself with your relevant laws regarding confidentiality, reproductive care, and rights of adolescents.

An important goal is to help adolescents bring their concerns or questions to their parents. **Encourage adolescents to discuss sensitive issues with their parents and offer to be present or help.** Although young people may believe that their parents would *“reject them if they only knew,”* you may be able to promote more open dialogue. Occasionally, you will encounter a parent who is very rigid and punitive. It is important to carefully assess the parents’ perspective prior to further discussion, and to obtain the explicit consent of the young person.

HEEADSSS Assessment

Obtaining an adequate psychosocial history from an adolescent offers you the ability to contextualize their lives. Since most adolescents have minimal

clinical problems, most of their medical issues stem from risky behaviors. The HEADSS assessment is a good guide.⁶⁴ Recently the HEADSS assessment was expanded to HEEADSSS (or HE²ADS³) to include questions about eating and safety.⁶⁵ The acronym stands for **H**ome environment, **E**ducation and employment, **E**ating, peer-related **A**ctivities, **D**rugs, **S**exuality, **S**uicide/depression, and **S**afety from injury and violence.^{64–66} It is analogous to the “review of systems” and is a valuable tool for assessing the physical, emotional, and social well-being of adolescents ([Box 25-48](#)).⁶⁶ The information you gather can then be used to provide appropriate support for your patient.

Box 25-48. HEEADSSS Assessment

Category	Sample Question Topics
Home environment	Who lives with you? How long have you lived there? Own room? What are relationships like at home? Recent moves or running away?
Education and employment	School/grade performance—any recent changes? Suspension, termination, dropping out? Favorite/least favorite class? Safety at school?
Eating	Likes and dislikes about one's body? Any recent changes in your weight or appetite? Any worries about weight? Worries about having food to eat?
Activities	With peers and family? Church, clubs, sports activities? Video games? History of arrests, acting out, crime?
Drugs and alcohol	Use of tobacco, vaping, alcohol, or drugs by peers, by teen, by family members?
Sexuality	Orientation? Dated anyone? Kissed anyone? Degree and types of sexual experience and acts? Number of partners? Sexually transmitted infections, contraception, pregnancy/abortion?
Suicide, depression, and self-harm	Have you thought about hurting yourself or someone else? Have you lost interest in things that you used to really enjoy?
Safety from injury and violence	History of accidents, physical or sexual abuse, or bullying? Concerns about online activities? Violence in home, school, or neighborhood? Access to firearms? Seatbelt use? Ridden with someone who was drunk or high? Any violence in school? Where you live? Ever been picked on or bullied? Ever felt the need to protect yourself?

SURVEILLANCE OF DEVELOPMENT: 11 TO 20 YEARS

Adolescence can be divided into three stages: early, middle, and late. Interview and examination techniques vary widely depending on the adolescent's physical, cognitive, and social–emotional levels of development.

Physical Development

Adolescence is the period of transition from childhood to adulthood. The physical transformation generally occurs over a period of years, beginning at an average age of 10 years in girls and 11 years in boys. On average, girls end pubertal development with a growth spurt by age 14 years and boys by age 16 years. [The age of onset and duration of puberty vary widely, although the stages follow the same sequence in all adolescents.](#) Early adolescents are preoccupied with these physical changes.

Cognitive Development

Although less obvious, cognitive changes during adolescence are as dramatic as changes in physique. [Most adolescents progress from concrete to formal operational thinking, acquiring an ability to reason logically and abstractly and to consider future implications of current actions \(Fig. 25-98\).](#)

Although the interview and examination resemble those of adults, keep in mind the wide variability in cognitive development of adolescents and their often erratic and still limited ability to see beyond simple solutions. Moral thinking becomes sophisticated with lots of time spent debating issues. Recent evidence shows that brain development (especially in the right prefrontal cortex) probably continues well into the twenties.



FIGURE 25-98. Rapid physical changes during adolescence provide wonderful opportunities for new activities.

Social and Emotional Development

Adolescence is a tumultuous time, marked by the transition from family-dominated influences to increasing autonomy and peer influence (Fig. 25-99).

The struggle for identity, independence, and eventually intimacy can lead to stress, health-related problems, and high-risk behavior. This struggle also provides an important opportunity for health promotion.

Box 25-49 demonstrates common developmental tasks or achievements of adolescence, typical characteristics you might note during the history, and

helpful health care approaches. Note that there can be a wide variability of ages at which adolescents go through these stages.

Box 25-49. Developmental Tasks of Adolescence

Task	Characteristic	Health Care Approaches
Early Adolescence (10- to 14-year-olds)		
Physical	Puberty (F: 10–14; M: 11–16)	Confidentiality; privacy
Cognitive	Concrete operational	Emphasis on short-term
Social identity	Am I normal? Peers increasingly important	Reassurance and positive attitude
Independence	Ambivalence (family, self, peers)	Support for growing autonomy
Middle Adolescence (15- to 16-year-olds)		
Physical	Females more comfortable, males often awkward	Support if patient varies from normal
Cognitive	Transition; many ideas, often highly emotional thinker	Problem solving; decision making, increased responsibility
Social identity	Who am I? Much introspection; global issues, sexuality	Nonjudgmental acceptance
Independence	Limit testing; experimental behaviors; dating	Consistency; limit setting
Late Adolescence (17- to 20-year-olds)		
Physical	Adult appearance	Minimal unless chronic illness
Cognitive	Formal operational (for many but not all)	Approach as an adult
Social identity	Role with respect to others; sexuality; future	Encouragement of identity to allow growth; safety and healthy decision-making
Independence	Separation from family; toward real independence	Support, anticipatory guidance



FIGURE 25-99. In adolescence, peers often become more influential than family.

Gender and Sexual Identity Formation among Adolescents

Discussing sexuality and gender may be difficult for adolescents and young adults, and many struggle with their sexual attractions and identity formation. Clinicians must create a welcoming, supportive, confidential and nonjudgmental environment for adolescents to talk about their emerging sexual identity and concerns about their sexual activities or feelings. In 2017, the CDC's national Youth Risk Behavior Survey found that of 118,803 high school students, 2.4% of youth identified as gay/lesbian, 8% as bisexual, and 4.2% were not sure of their sexual orientation. It also found that 1.8% of youth identified as transgender.⁶⁷ Similarly, in 2016, the Minnesota Student Survey of 80,929 students in 9th and 11th grades found that 2.7% of students labeled their gender identity as transgender or gender nonconforming.⁶⁸

Research shows lesbian, gay, bisexual, transgender, and queer (LGBTQ) youth value the opportunity to discuss their gender and sexuality with their clinician, but they often delay disclosing their sexuality until the clinician has built a trusting relationship with the patient. One study found that only 35% of

LGBTQ youth reported that their clinician knew that they were LGBTQ.^{69,70} When initiating this conversation, it is important that the clinician emphasize and practice confidentiality to allow for a more open discussion. It is not the role of the clinician to inform parents or guardians about a teenager's sexual or gender identity, as doing so could expose the youth to harm.⁷¹

It is important to understand that being LGBTQ is not abnormal and is not inherently a risk factor for high-risk behaviors or adverse health outcomes. Many LGBTQ youth experience discrimination and are negatively impacted by the presence of stigma from homophobia, transphobia, and heterosexism. This can damage the emerging self-image of an LGBTQ youth and result in psychological distress and an increase in high-risk behaviors. Ostracism, bullying, and parental rejection remain common and can lead to physical and emotional abuse and the possibility of homelessness. This is often associated with health disparities and may result in poor health outcomes in the areas of mental health and suicide risk, substance abuse, and STIs.⁶⁷ Clinicians should be aware of these disparities and appropriately screen for signs of bullying, depression and suicide risk, as well as help adolescents identify their protective factors and strengths and build upon their existing talents.¹⁸ Studies show that with the necessary support and guidance, LGBTQ youth are quite resilient and are able to develop as adults with sexual and gender identities that are associated with little or no significant increase in high-risk behaviors compared with peers.⁷²

PHYSICAL EXAMINATION: GENERAL APPROACH

The sequence and content of the physical examination of the adolescent are similar to those in the adult. Keep in mind, however, issues unique to adolescents such as puberty, growth, development, family and peer relationships, sexuality, healthy decision making, and high-risk behaviors.

As in middle childhood, modesty is important. The patient should remain dressed until the examination begins (Fig. 25-100). Leave the room while the patient puts on a gown. Not all adolescents are willing to don a gown, so partially uncovering as the examination proceeds to preserve the patient's

modesty is important. Most adolescents older than 13 years prefer to be examined without a parent in the room, but this depends on the patient's developmental level, familiarity with the examiner, relationship with the parent, and culture. Ask younger adolescents and their parent their preferences. In fact, it is safest to have a chaperone in the room regardless of patient gender when examining a patient's breasts or genitalia. It is best to discuss the issue of chaperones with patients/parents and record the shared decision in the clinical chart; some U.S. states and many organizations.⁷³



FIGURE 25-100. Some adolescents will request to remain in their clothes.

TECHNIQUES OF EXAMINATION

Somatic Growth: Height and Weight

Adolescents should wear gowns to be weighed or have them remove their shoes and heavy clothing. This is particularly important for adolescents being evaluated for underweight problems. Ideally, serial weights (and heights) should use the same scale.

Both obesity and eating disorders (*anorexia and bulimia*) are major public health problems requiring regular assessments of weight, monitoring for complications, and promoting healthy choices and self-concept.

Vital Signs

Ongoing evaluations of blood pressure are important for adolescents.⁶³ The average heart rate from age 10 to 14 years is 85 beats per minute, with a range of 55 to 115 beats per minute considered normal. Average heart rate for those 15 years and older is 60 to 100 beats per minute. Percentiles for blood pressure are shown on p. 951.

Causes of sustained hypertension for this age group include primary hypertension, renal parenchymal disease, and drug use.

Skin

Examine the adolescent's skin carefully. Many adolescents will have concerns about various skin lesions, such as acne, dimples, blemishes, warts, and moles. Pay particular attention to the face and back in examining adolescents for acne. Stretch marks have become more common with the epidemic of obesity.

Adolescent acne, a common skin condition, tends to resolve eventually, but often benefits from proper treatment. It tends to begin during middle to late puberty.

Many adolescents spend considerable time in the sun and at tanning salons. You may detect this during a comprehensive health history or by noticing signs of tanning during the physical examination. This is a good opportunity to counsel adolescents about the dangers of excessive ultraviolet exposure, the need for sunscreen, and the risks of tanning salons.

See Table 25-3, "Warts, Lesions That Resemble Warts, and Other Raised Lesions," on p. 1064. Moles or benign nevi may appear during adolescence.

Counsel older adolescents to begin performing a regular self-examination of the skin, as shown on p. 1046.

Head, Eyes, Ears, Nose, Mouth, and Neck

The examination of these body parts is generally the same as for adults. The methods used to examine the eye, including testing for visual acuity, are the same as those for adults. Refractive errors become common, and it is important to test visual acuity monocularly at regular intervals, such as during the annual health supervision visit.

The ease and techniques of examining the ears and testing the hearing approach the methods used for adults. There are no ear, mouth, throat, or neck abnormalities or variations of normal unique to this age group.

An adolescent with persistent fever, sore throat, swollen tonsils, and cervical lymphadenopathy may have *streptococcal pharyngitis* or *infectious mononucleosis*.

Thorax and Lungs

The technique for examining the lungs of adolescents is the same as the technique for adults.

Breasts

Physical changes in a girl's breasts are one of the first signs of puberty. As in most developmental changes, there is a systematic progression. Generally, over a 4-year period, the breasts progress through five stages, called Tanner stages or *Tanner sex maturity rating* stages, as shown in [Box 25-50](#). Breast buds in the preadolescent stage enlarge, changing the contour of the breasts and areola. The areola also darkens in color. These stages are accompanied by the development of pubic hair and other secondary sexual characteristics, as shown on p. 1025. Menarche usually occurs when a girl is in breast stage 3 or 4. By then, she has passed her peak growth spurt (see [Box 25-50](#)).

Breast buds (pea-size firm masses inferior to the nipple) are common among both girls and boys entering puberty or during early puberty. They are benign.

Box 25-50. Sexual Maturity Ratings in Girls: Breasts

Stage 1

Preadolescent: elevation of nipple only

Stage 2



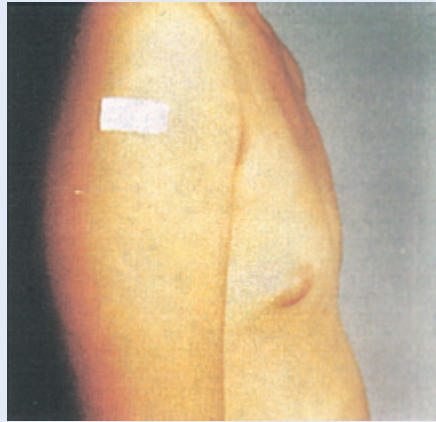

Breast bud stage: elevation of breast and nipple as a small mound; enlargement of areolar diameter

Stage 3



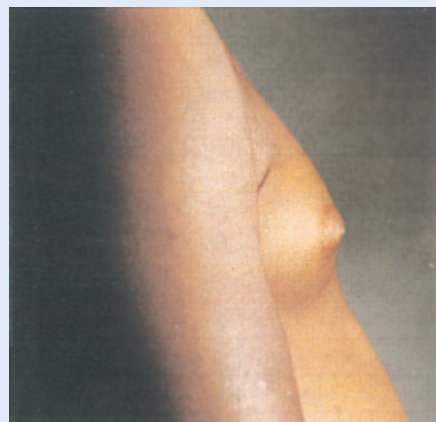

Further enlargement of elevation of breast and areola, with no separation of their contours

Stage 4



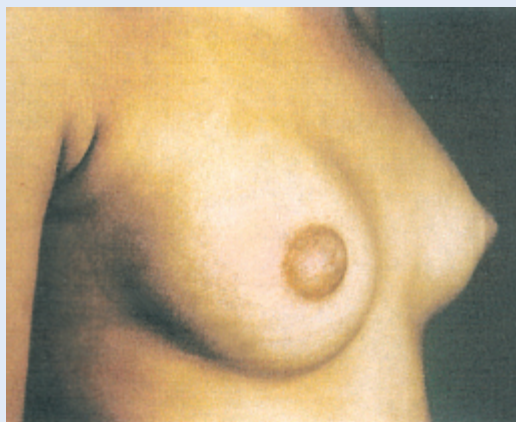

Projection of areola and nipple to form a secondary mound above the level of breast

Stage 5



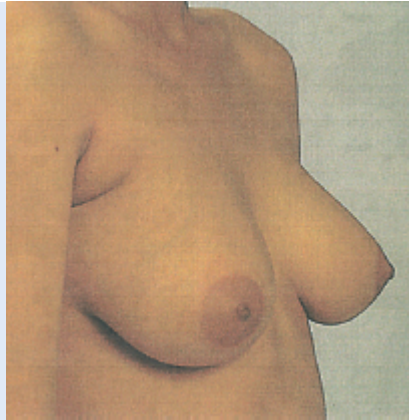

Mature stage: projection of nipple only; areola has receded to general contour of the breast (although in some normal individuals the areola continues to form a secondary mound)

Source: Photos republished with permission of American Academy of Pediatrics from Bourdony CJ et al. Assessment of Sexual Maturity Stages in Girls. Elk Grove Village: American Academy of Pediatrics, 1995; permission conveyed through Copyright Clearance Center, Inc.

For years, the normal range for onset of breast development and pubic hair was 8 to 13 years (average, 11 years), with earlier onset considered abnormal.⁷⁻⁷⁶ Some studies suggest that the *lower age cutoff should be as low as age 7 years for white girls and 6 years for African American and Hispanic girls*. Breast development varies by age, race, and ethnicity.^{74,76} Breasts develop at different rates in approximately 10% of girls, with resultant asymmetry of size or Tanner stage. Reassurance that this generally resolves is helpful to the patient.

Breast asymmetry is common in adolescents, particularly when adolescents are between Tanner stages 2 and 4. This is nearly always a benign condition.

Guidelines for the usefulness of clinical breast examinations by a clinician are changing, and the American Cancer Society no longer recommends clinical breast examinations for women of any age to screen for breast cancer.⁷⁷ However, professional organizations consistently recommend providing female patients with instructions for self-examination (see p. 1046). It is useful to begin this process with adolescent females. In the event of a clinical breast examination, a chaperone (parent or nurse) should assist male or all clinicians.

Many adolescent boys develop *gynecomastia* (enlarged breasts) on one or both sides. Although usually slight, it can be

embarrassing. It often resolves in a few years.

Masses or nodules in the breasts of adolescent girls should be examined carefully. They are usually *benign fibroadenomas* or cysts; less likely, etiologies include abscesses or lipomas. Breast carcinoma is extremely rare in adolescence and nearly always occurs in families with a strong history of the disease.⁷⁸

Breasts in boys consist of a small nipple and areola. During puberty, about one-third of boys develop a breast bud 2 cm or more in diameter, usually in one breast. Boys who are obese may develop substantial breast tissue.

Heart

The technique and sequence of examination are the same as those for adults. Murmurs are a continued cardiovascular issue for evaluation.


The benign *pulmonary flow murmur* is a grade I–II/VI soft, non-harsh murmur with the timing characteristics of an ejection murmur, beginning after the first sound and ending before the second sound, but without the marked crescendo–decrescendo quality of an organic ejection murmur (Box 25-51). If you hear this murmur, evaluate whether the pulmonary closure sound is of normal intensity and whether splitting of the second heart sound is eliminated during expiration. An adolescent with a benign pulmonary ejection murmur will have normal intensity and normally split S₂.

A pulmonary flow murmur accompanied by a fixed split second heart sound suggests right-heart volume load such as an *atrial septal defect*.

The pulmonary flow murmur may also be heard in the presence of volume overload from any cause such as chronic anemia and following exercise. It may persist into adulthood.

Box 25-51. Location and Characteristics of Benign Heart Murmurs in Adolescents



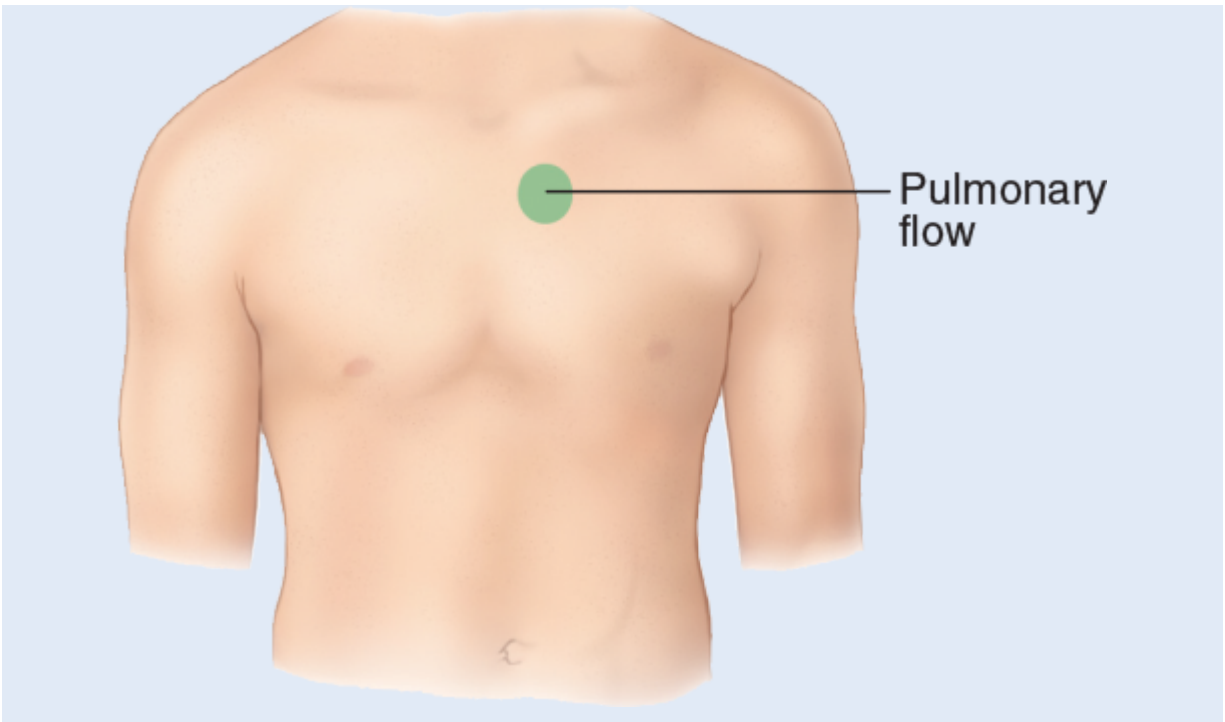

Typical Age	Name	Characteristics	Description and Location
Older child, adolescence and later	<i>Pulmonary flow murmur</i>	 S_1 S_2	Grade I-II/VI soft, nonharsh Ejection in timing Upper left sternal border Normal P_2

Abdomen

Techniques of abdominal examination are the same as for adults. The size of the liver approaches the adult size as the teen progresses through puberty and is related to the adolescent's overall height. Although data are lacking about the usefulness of different techniques to assess liver size, it is likely that evidence from adult studies apply, particularly for older adolescents. Palpate the liver. If it is nonpalpable, hepatomegaly is highly unlikely. If you can palpate the lower edge, use light percussion to assess liver span.

Hepatomegaly in teens may be from infections such as *hepatitis* or *infectious mononucleosis*, *inflammatory bowel disease*, or *tumors*.

Splenomegaly in an adolescent who has had sore throat and fever, may be a sign of *infectious mononucleosis*.

Male Genitalia

The genital examination of the adolescent boy proceeds like the examination of the adult male. Be aware of the embarrassment many boys experience during this aspect of the examination. Important anatomical changes in the male genitalia accompany puberty and help to define its progress. The first reliable sign of puberty ([Fig. 25-101](#)), starting between ages 9 and 13.5 years is an increase in the size of the testes. Next, pubic hair appears, along with progressive enlargement of the penis. The complete change from preadolescent to adult anatomy requires about 3 years, with a range of 1.8 to 5 years.

Delayed puberty is suspected in boys who have no signs of pubertal development by 14 years of age.

[An axiom of development is that pubertal changes follow a well-established sequence.](#) The age range for start and completion is wide, but the sequence for each boy is the same (see [Fig. 25-101](#)). This progression is helpful when counseling anxious adolescents about current and future maturation and the wide range of normal for puberty.



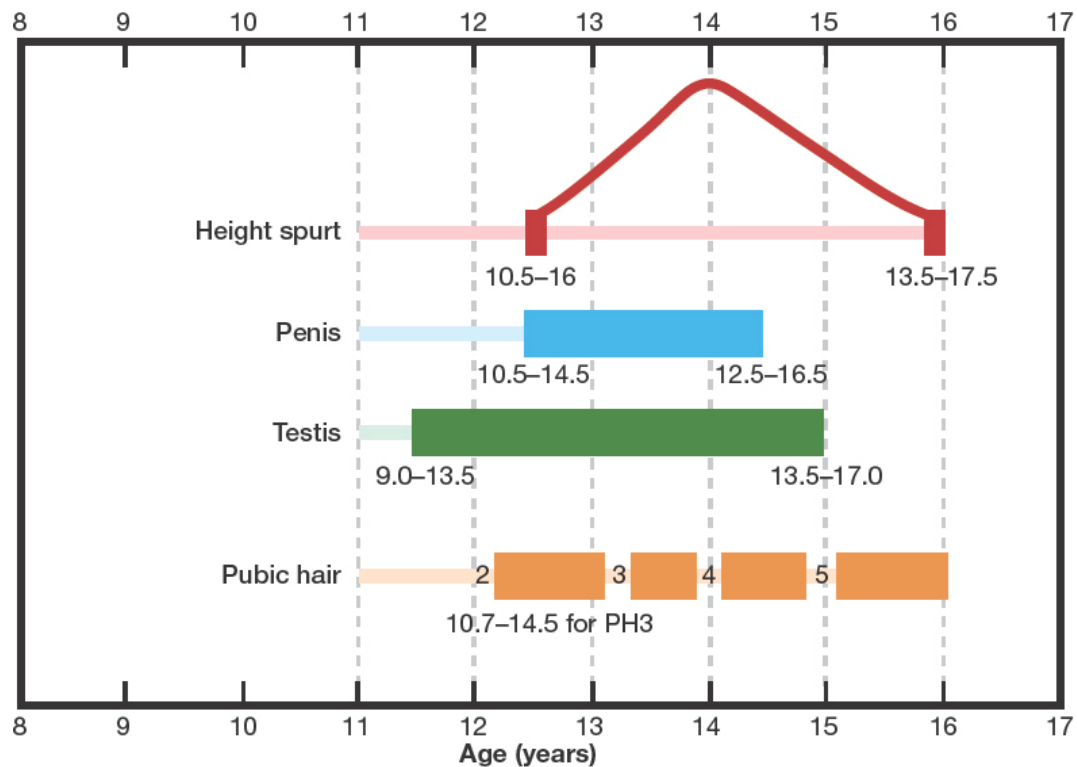

Numbers below the bars indicate the ranges in age within which the changes occur.

FIGURE 25-101. Pubertal changes in male adolescents.

When examining the adolescent male, assign a *sexual maturity rating*. The five stages of sexual development, first described by Tanner, are outlined and illustrated in [Box 25-52](#). These involve changes in the penis, testes, and scrotum. In about 80% of men, pubic hair spreads farther up the abdomen in a triangular pattern pointing toward the umbilicus; this phase is not completed until the 20s.





The most common cause of delayed puberty in males is *constitutional delay*, frequently a familial condition involving delayed bone and physical maturation, but normal hormonal levels.

Although nocturnal or daytime ejaculation tends to begin around Sexual Maturity Rating 3, a finding on either history or physical examination of penile discharge may indicate a *sexually transmitted infection*.

In addition to constitutional delay, less common causes of delayed puberty in boys include *primary* or *secondary* hypogonadism as well as congenital GnRH deficiency.⁷⁹

Box 25-52. Sexual Maturity Rating in Boys

In assigning sexual maturity rating in boys, observe each of the three characteristics separately because they may develop at different rates. Record two separate ratings: pubic hair and genital. If the penis and testes differ in their stages, average the two into a single figure for the genital rating. These photos demonstrate pubertal development in an uncircumcised male.

		Pubic Hair	Penis	Testes and Scrotum
Stage 1		Preadolescent—no pubic hair except for the fine body hair (vellus hair) similar to that on the abdomen	Preadolescent—same size and proportions as in childhood	Preadolescent—same size and proportions as in childhood
Stage 2		Sparse growth of long, slightly pigmented, downy hair, straight or only slightly curled, chiefly at the base of the penis	Slight or no enlargement	Testes larger; scrotum larger, somewhat reddened, and altered in texture
Stage 3		Darker, coarser, curlier hair spreading sparsely over the pubic symphysis	Larger, especially in length	Further enlarged
Stage 4		Coarse and curly hair, as in the adult; area covered greater than in stage 3, but not as great as in the adult and not yet including the thighs	Further enlarged in length and breadth, with development of the glans	Further enlarged; scrotal skin darkened
Stage 5		Hair adult in quantity and quality, spreads to the medial surfaces of the thighs but not up over the abdomen	Adult in size and shape	Adult in size and shape

Source: Photos reprinted from Wales JKH, Wit JM. *Pediatric Endocrinology and Growth*. 2nd ed. W.B. Saunders; 2003. Copyright © 2003 Elsevier. With permission.

Observe the penis for sores and discharge as you would in an adult male.

In uncircumcised males, the foreskin should be easily retractable by adolescence. This is also an opportunity to discuss normal hygiene. Discuss testicular examination in older boys by age 18 years.

Female Genitalia

The external examination of adolescent female genitalia proceeds in the same manner as for school-aged children. If clinically necessary to perform a pelvic examination, the technique is the same as for an adult female. Of note, indications for performing pelvic examinations in adolescents have become much more stringent. When performing a pelvic examination, a full explanation of the steps of the examination, demonstration of the instruments, and a gentle, reassuring approach are necessary because the adolescent is usually quite anxious. A chaperone (parent or nurse) must be present.

Vaginal discharge in a young adolescent should be treated as in the adult. Causes include *physiologic leukorrhea*, sexually transmitted infections from consensual sexual activity or sexual abuse, bacterial vaginosis, foreign body, and external irritants.

An adolescent's first pelvic examination should be performed by an experienced health care provider. Routine pelvic examination is not recommended for adolescents.

A girl's initial signs of puberty are hymenal thickening and redundancy secondary to estrogen, widening of the hips, and beginning of a height spurt, although these changes are difficult to detect.

The first easily detectable sign of puberty is usually the appearance of breast buds although pubic hair sometimes appears earlier. The average age of the appearance of pubic hair has decreased in recent years, and current consensus is that the appearance of pubic hair as early as 7 years can be normal, particularly in dark-skinned girls who develop secondary sexual characteristics at an earlier age.

Pubertal development prior to the normal age range may signify *precocious puberty* which has a variety of endocrine and central nervous system causes. *Premature adrenarche* is usually

benign, but may occasionally be associated with polycystic ovary syndrome, insulin resistance, and metabolic syndrome.

Assign a sexual maturity rating to every female, irrespective of chronologic age. The assessment of sexual maturity in girls is based on both growth of pubic hair and the development of breasts.⁷⁵ The sexual maturity rating of pubic hair growth is shown in [Box 25-53](#). Counsel girls about this sequence and their current stage.

See p. 979 for breast development assessment.

Delayed puberty (no breasts or pubic hair development by age 12 years) is usually caused by inadequate gonadotropin secretion from the anterior pituitary due to defective hypothalamic GnRH production. A common cause is *anorexia nervosa*.

Box 25-53. Sexual Maturity Ratings in Girls: Pubic Hair

Stage 1

Preadolescent—no pubic hair except for the fine body hair (vellus hair) similar to that on the abdomen

Stage 2



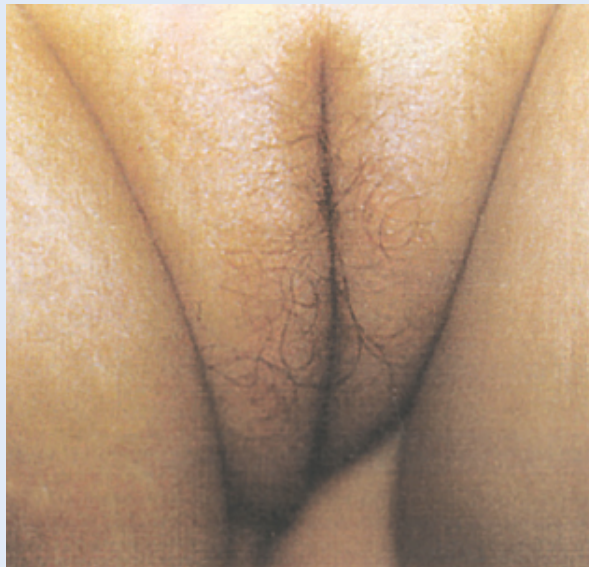

Sparse growth of long, slightly pigmented, downy hair, straight or only slightly curled,

Stage 3



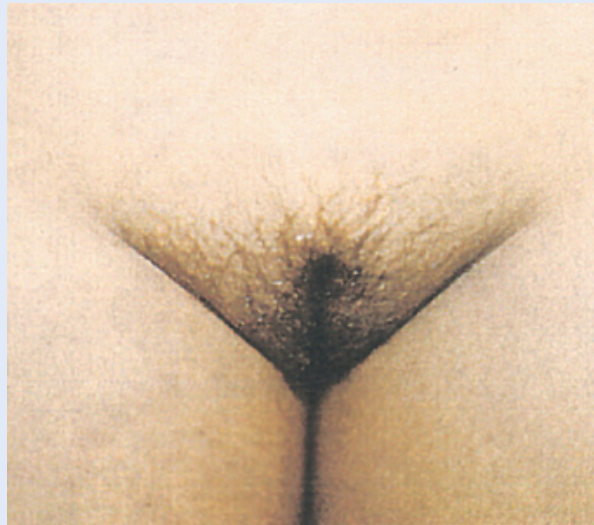

Darker, coarser, curlier hair, spreading sparsely over the pubic symphysis

chiefly along the labia

Stage 4



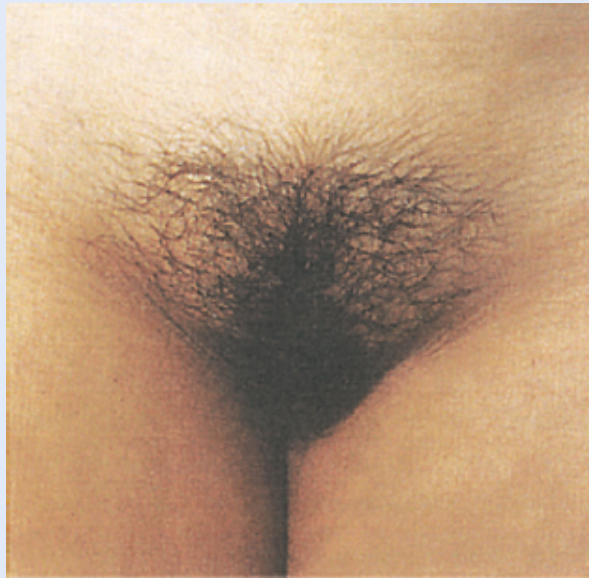

Coarse and curly hair as in adults; area covered greater than in stage 3 but not as great as in the adult and not yet including the thighs

Stage 5



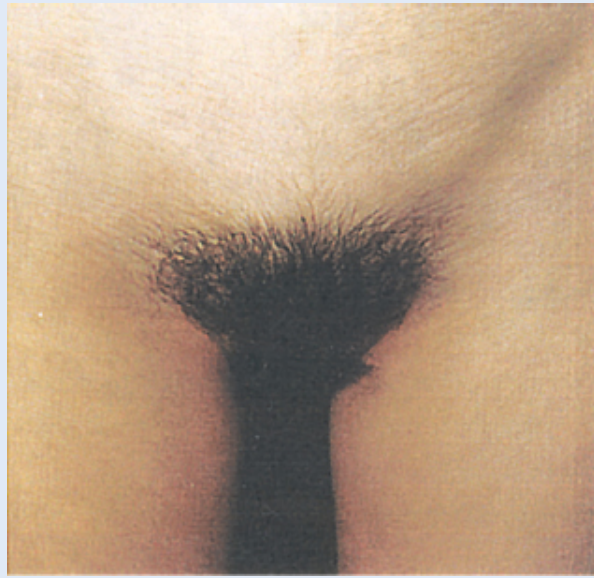

Hair adult in quantity and quality, spreads on the medial surfaces of the thighs but not up over the abdomen

Source: Photos republished with permission of American Academy of Pediatrics from Bourdony CJ et al. Assessment of Sexual Maturity Stages in Girls. Elk Grove Village: American Academy of Pediatrics, 1995; permission conveyed through Copyright Clearance Center, Inc.

Amenorrhea in adolescence can be primary (no menarche by age 16 years) or secondary (cessation of menses in an adolescent who had previously menstruated). While primary amenorrhea is usually due to anatomic or genetic causes, secondary amenorrhea can be due to a variety of etiologies such as *stress, excessive exercise, and eating disorders*.

Although there is a wide variation in the age of onset and completion of puberty in girls, the stages occur in a predictable sequence, as shown in [Figure 25-102](#).

Delayed puberty in an adolescent female below the third percentile in height may be from *Turner syndrome or chronic disease*. The two most common causes of delayed sexual

development in an extremely thin adolescent girl are *anorexia nervosa* and *chronic disease*.



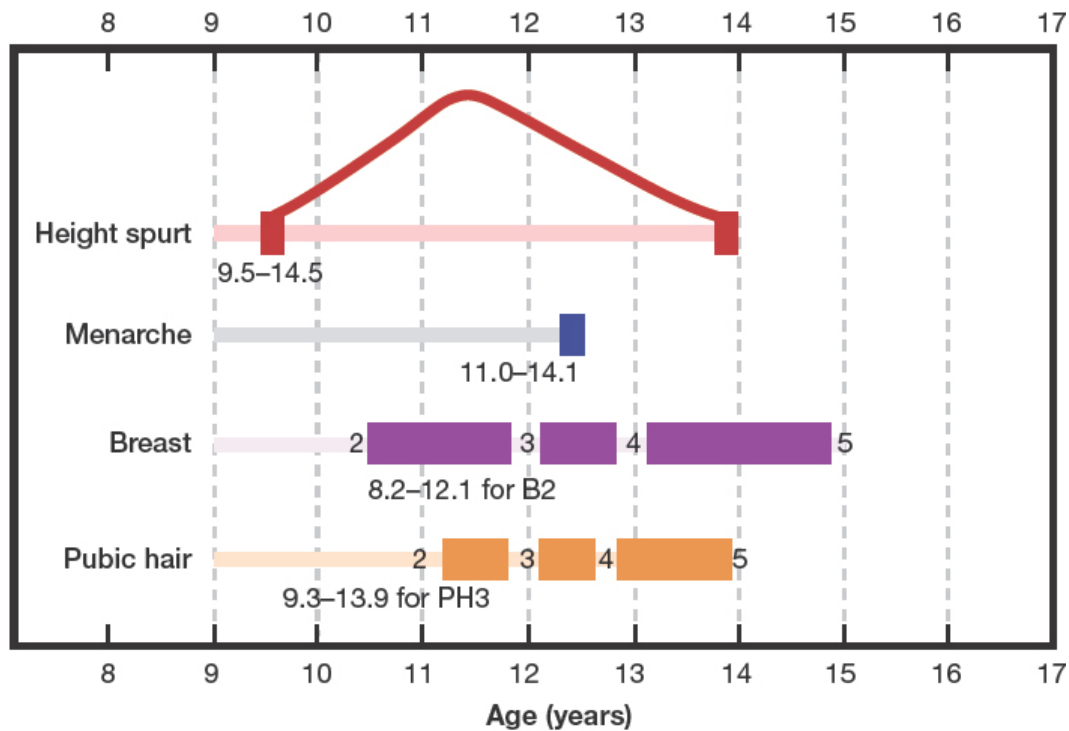

Numbers below the bars indicate the ranges in age within which the changes occur.

FIGURE 25-102. Pubertal changes in female adolescents.

Obesity in females can be associated with early onset of puberty.

Rectum and Anus

The examination of the rectum and anus is the same as for adults. Routine rectal examination is not recommended for adolescents unless there is a particular concern.

Musculoskeletal System

Evaluations for scoliosis and screening for participation in sports (pp. 1057–1059) remain common components of examination in adolescents. Other segments of the musculoskeletal examination are the same as for adults.

Assessing for Scoliosis.

First, examine the patient standing assessing symmetry of shoulders, scapula, and hips. Then have the child bend forward with the knees straight and head hanging straight down between extended arms (*Adams forward bend test*). Next, evaluate any asymmetry in positioning.

Scoliosis in a young child is unusual and abnormal; mild scoliosis in an older child occurs in 2% to 4% of adolescents. Scoliosis appears as an asymmetrical rise in the thoracic region (as shown in Fig. 25-103) or lumbar region, or both.

If you detect scoliosis use a *scoliometer* to test for the degree of scoliosis. Ask the adolescent to bend forward again as previously described. Place the scoliometer over the spine at a point of maximum prominence making sure that the spine is parallel to the floor at that point, as shown in Figure 25-103. If needed, move the scoliometer up and down the spine to find the point of maximal prominence. An angle greater than 7 degrees on the scoliometer is a reason for concern and often used as a threshold for referral to a specialist. Of note, the sensitivity and specificity of both the Adams forward bend test and scoliometer vary greatly according to the skill and experience of the examiner.



FIGURE 25-103. Measure and record scoliosis with a scoliometer.

Several types of *scoliosis* may present during childhood. *Idiopathic scoliosis* (75% of cases), seen mostly in girls, is usually detected in early adolescence. As seen in the adolescent girl in [Figure 25-103](#), the right hemithorax is generally more prominent. Other causes include neuromuscular and congenital.

You can also use a *plumb line*, a string with a weight attached, to assess symmetry of the back ([Fig. 25-104](#)). Place the top of the plumb line at C7 and have the child stand straight. The plumb line should extend to the gluteal crease (not shown).



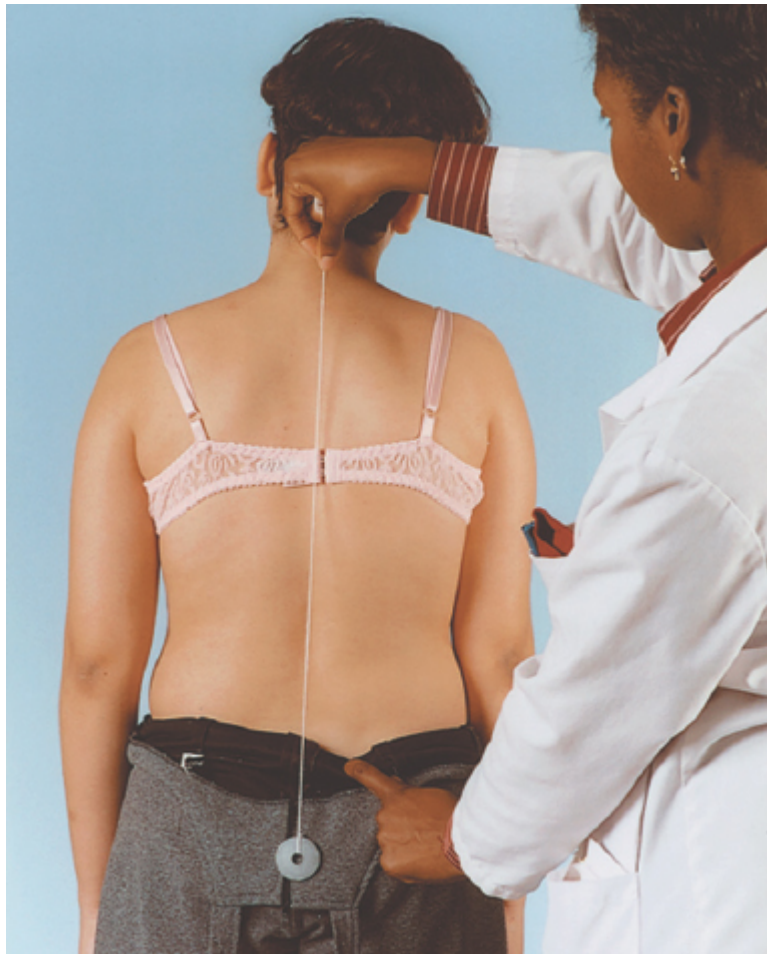

FIGURE 25-104. Measuring scoliosis with a plumb line.

Scoliosis is more common among children and adolescents with neurologic or musculoskeletal abnormalities.

Apparent scoliosis, including an abnormal plumb line test, can be caused by a *leg-length discrepancy* (see p. 1031).

The remainder of the musculoskeletal examination is similar to that for adults, except for the sports preparticipation screening examination described below.

Sports Preparticipation Physical Evaluation.

Millions of children and adolescents participate in organized sports and often require “medical clearance.” Start the evaluation with a thorough

medical history focusing on cardiovascular risk factors, prior surgeries, prior injuries, other medical problems, and a family history.

In fact, a complete history is the most sensitive and specific part of the evaluation for detection of risk factors or abnormalities that would preclude participation in sports. The preparticipation physical evaluation is often one of the few times a healthy adolescent will see a clinical professional, so it is important to include some screening questions and anticipatory guidance (see the discussion in Health Promotion and Counseling, pp. 1060–1061). Finally, perform a general physical examination, with special attention to the heart and lungs and a vision and hearing screening. Include a focused, thorough musculoskeletal examination, looking for weakness, limited range of motion, and evidence of previous injury.

Important risk factors for sudden cardiovascular death during sports include episodes of dizziness or palpitations, prior syncope (particularly if associated with exercise), or family history of sudden death or cardiomyopathy in young or middle-aged relatives.

During the preparticipation sports physical examination, assess carefully for cardiac murmurs and wheezing in the lungs. Also, if the adolescent has had head injuries or a concussion,⁸⁰ perform a careful, focused neurologic examination.^{81,82}

A 2-minute preparticipation screening musculoskeletal examination shown in Box 25-54 has been recommended by some experts.^{81,82}

Box 25-54. Screening Musculoskeletal Examination for Sports

Position and Instruction to Patient

Step 1: Stand straight, facing forward. Note for any asymmetry or swelling of joints.

Step 2: Move neck in all directions. Note for any loss of range of motion.



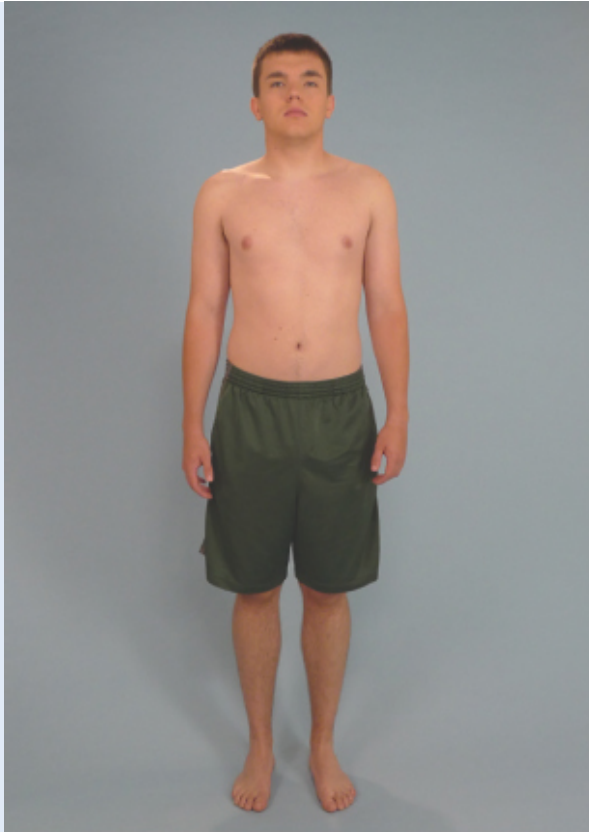

Step 3: Shrug shoulders against resistance. Note for any weakness of shoulder, neck, or trapezius muscles.



Step 5: Hold arms out to side with elbows bent 90 degrees; raise and lower arms. Note for any loss of external rotation and injury of glenohumeral joint.



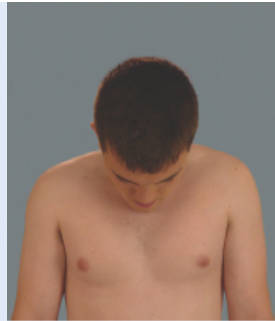

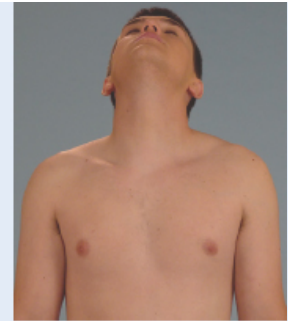

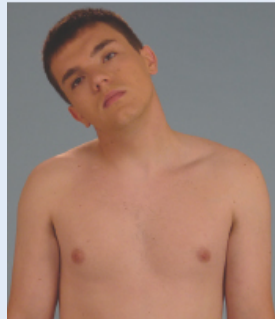

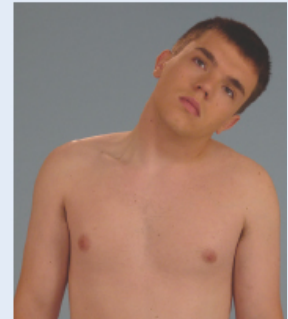

Step 4: Hold arms out to the side against resistance, and actively raise arms over the head. Note for any loss of strength of deltoid muscle.



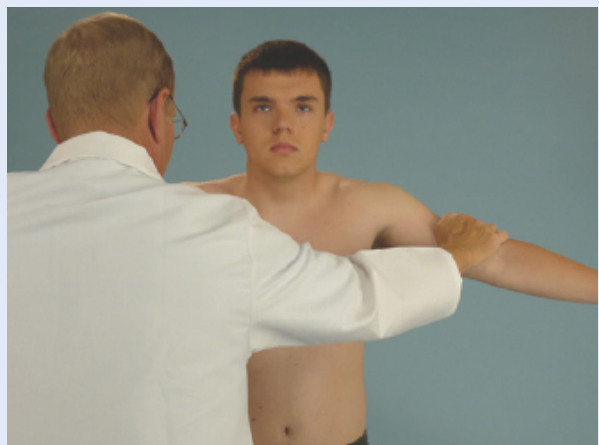

Step 6: Hold arms out, completely bend, and straighten elbows (should be able to easily touch the shoulder). Note for any reduced range of motion of elbow.



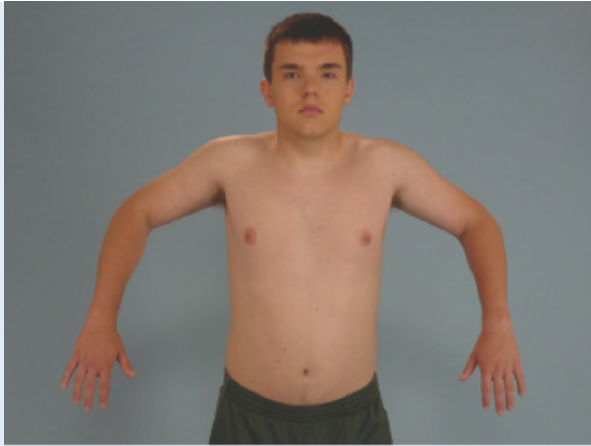

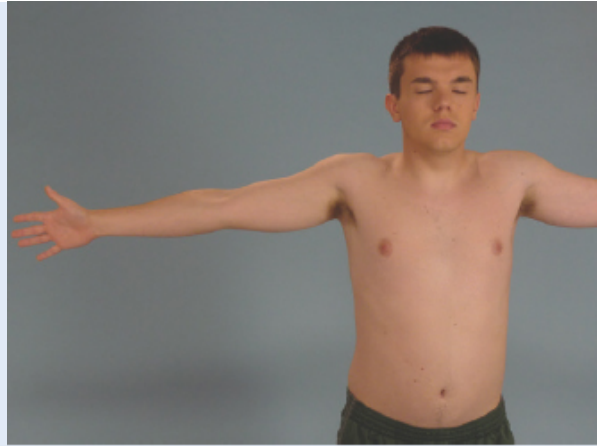

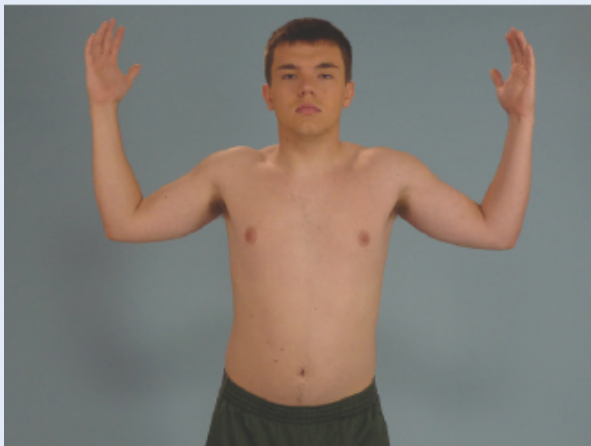

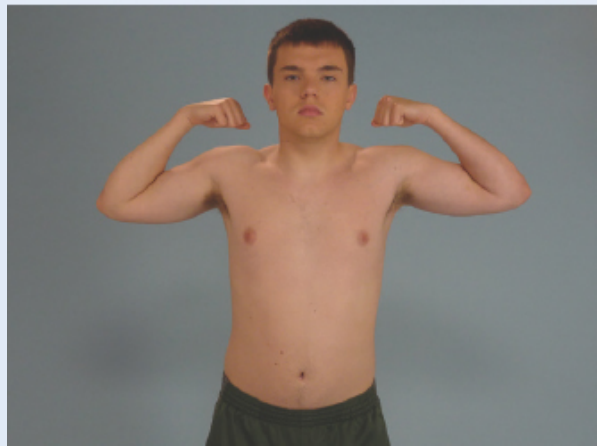

Step 7: Hold arms down, bend elbows 90 degrees, and pronate and supinate forearms. Note for any reduced range of motion from prior injury to forearm, elbow, or wrist.

Step 8: Make a fist, clench, and then spread fingers. Note for protruding knuckle, reduced range of motion of fingers from prior sprain or fracture.





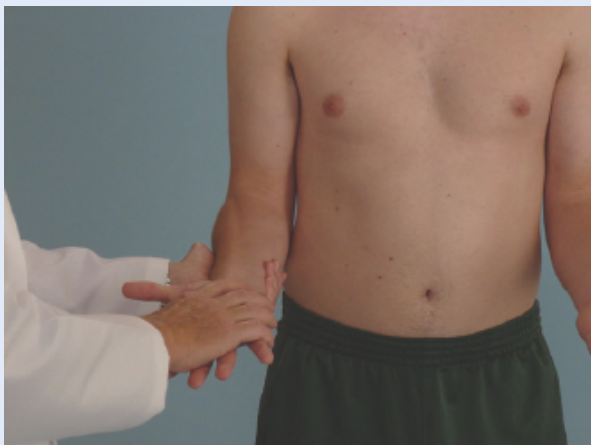

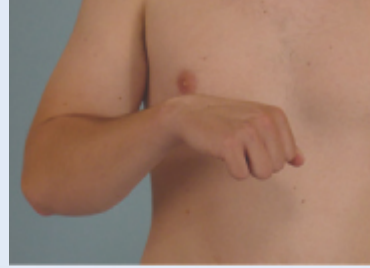

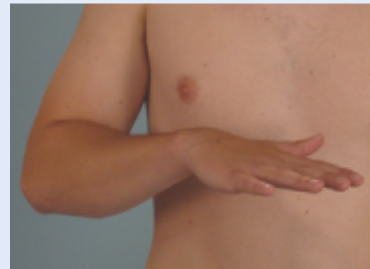

Step 9: Squat and duck-walk for four steps forward. Note for inability to fully flex knees and difficulty standing up from prior knee or ankle injury.

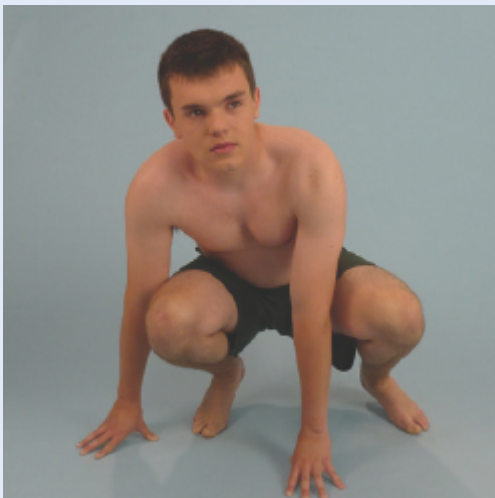

Step 11: Bend forward with knees straight and touch toes. Note any asymmetry from scoliosis and twisting of back from low back pain.

Step 10: Stand straight with arms at sides, facing back. Check whether shoulders, scapula, and hips are even. Note for asymmetry from scoliosis, leg-length discrepancy, or weakness from prior injury.



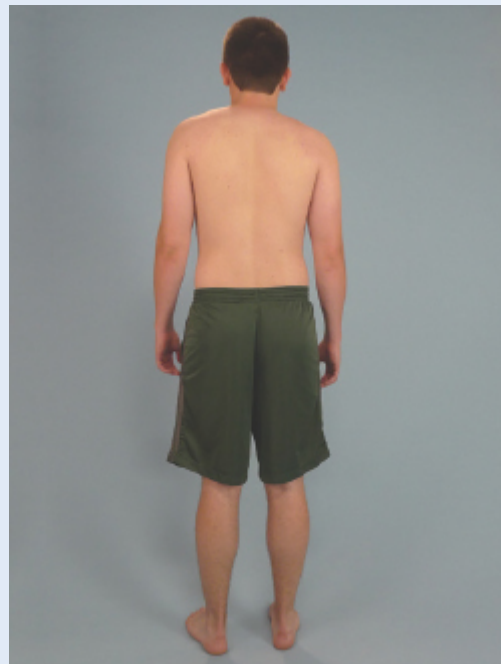

Step 12: Stand on heels and rise to the toes. Note any wasting of calf muscles from prior ankle or Achilles tendon injury.



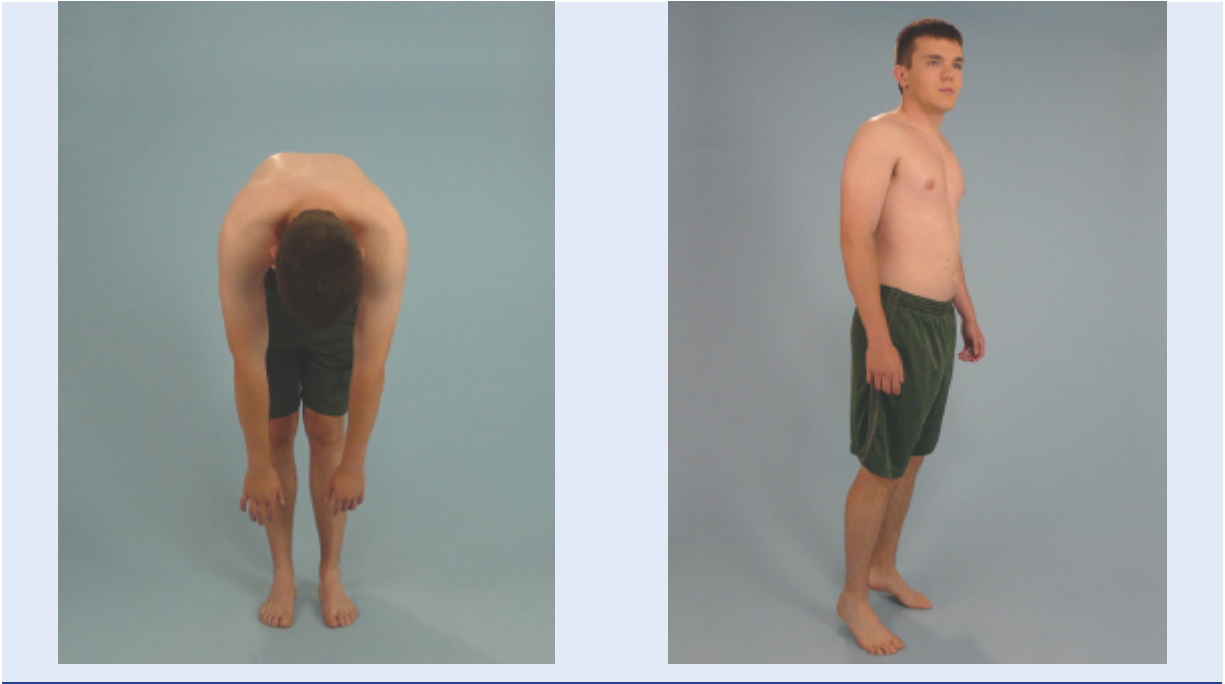

Nervous System

The neurologic examination of the adolescent and the adult is the same. Assess the adolescent's developmental achievement according to age-specific milestones, as described on pp. 936–939.

RECORDING YOUR FINDINGS

The format of the clinical record is the same for both children and adults. Although the sequence of the physical examination may vary, convert your clinical findings into the same order of the traditional written or electronic format.

Initially, you may use sentences to describe your findings; later you will use phrases. The style here contains phrases appropriate for most write-ups. As you read through this write-up, you will note some atypical findings. Try to test yourself. See if you can interpret these findings. You will also note the modifications necessary to accommodate reports from the small child's parent, rather than from the child.

The write-up of the note for the history and physical examination of the adolescent mirrors that of the adult or younger child (p. 993). Remember to include the key elements of the HEEADSSS evaluation in the history section of the write-up.

HEALTH PROMOTION AND COUNSELING: EVIDENCE AND RECOMMENDATIONS

The AAP recommends annual health supervision visits for adolescents.¹⁸ Be sure to include health promotion during all health encounters with youth. Adolescents with chronic problems or high-risk behaviors may require additional visits for health promotion and anticipatory guidance.

Most chronic diseases of adults have their antecedents in childhood or adolescence. For example, obesity, cardiovascular disease, addiction (to drugs, tobacco, or alcohol), and depression are all influenced by childhood and teen experiences and by behaviors established during adolescence. For example, most obese adults were obese as adolescents or had abnormal indicators such as elevated BMI scores. As a second example, almost all adults who are addicted to tobacco began their tobacco habits before 18 years. Therefore, a major component of health promotion for adolescents includes discussions about health behaviors or habits (Fig. 25-105). Effective health promotion can help patients develop healthy habits and lifestyles and avoid several chronic health problems.



FIGURE 25-105. Inquire about and encourage adolescents to participate in healthy activities.

Because some health promotion topics involve confidential issues such as mental health, addiction, sexual behavior, and eating disorders, speak to adolescents (particularly older youth) privately during part of a visit that involves health supervision. Self-completed screening questionnaires can be completed before the visit to facilitate comprehensive assessment of youth risk behaviors. This approach saves time so that you can better address the specific risk behaviors the adolescent endorses during the visit. The AAP's Bright Futures has guidelines for preventive services for adolescents (Box 25-55).¹⁸

Box 25-55. Components of a Health Supervision Visit for Adolescents Ages 11 to 18 Years

Discussions with Parents

- Address parent concerns
- Provide advice about supervision, encouraging progressively responsible decision making
- Ask about school, activities, social interactions
- Assess youth's behaviors and habits, mental health

Discussions with Adolescent

Immunizations

- See schedule from the AAP

Anticipatory Guidance—Teen

- *Promote Healthy Habits and Behaviors:*
 - Injury and illness prevention
 - Seat belts, drunk driving, helmets, sun, weapons
 - Nutrition
 - Healthy meals/snacks, obesity prevention

- *Social and Emotional*: mental health, friends, family, gender identity
- *Physical Development*: puberty, self-concept
- *Behaviors and Habits*: nutrition, exercise, TV or computer screen time, drugs, alcohol, tobacco, e-cigarettes, sleep
- *Relationships and Sexuality*: dating, sexual activity, sexual orientation, forced sex
- *Family Functioning*: relations with parents and siblings
- *School Performance*: activities, strengths, goals
- Oral health: dentist, brushing
 - Physical activity and screen time
- *Sexuality*:
 - Confidentiality, sexual behaviors, safer sex, contraception if needed
- *High-Risk Behaviors*:
 - Prevention strategies
 - Parent–teen interaction, peer interactions
 - Communication, rules
- *Social Achievement*:
 - Activities, school, future
 - Community interaction
 - Resources, involvement

Physical Examination

- Perform a careful examination; note growth parameters, sexual maturity ratings

Screening Tests

- Vision and hearing, blood pressure; consider hematocrit (in females); assess emotional health and risk factors (using a validated instrument)

Anticipatory Guidance—Parent

- Positive interactions, support, safety, limit setting, family values, modeling behaviors, increased responsibility

Table 25-1. Abnormalities in Heart Rhythm and Blood Pressure

Supraventricular Tachycardia



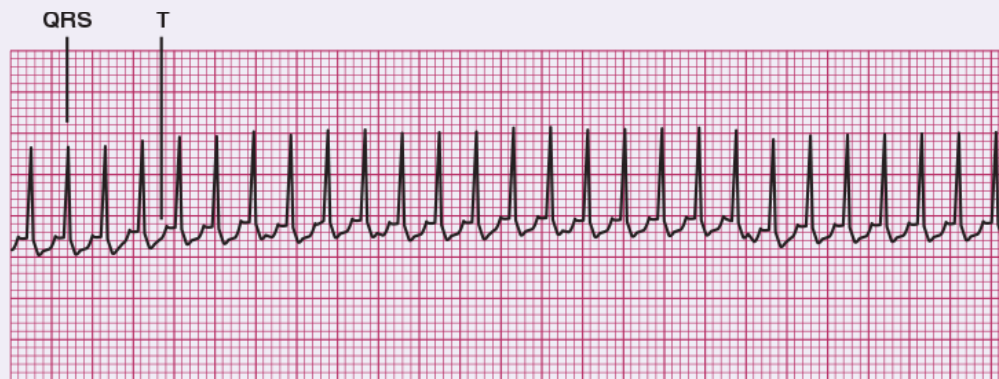

Paroxysmal supraventricular tachycardia (PSVT) is the most common dysrhythmia in children. Some infants with SVT look well or may be somewhat pale with tachypnea but have a heart rate of ≥ 220 beats per minute. Others are ill and in cardiovascular collapse. P waves have different morphology or are not seen.

SVT in infants is usually sustained, requiring clinical therapy for conversion to a normal rate and rhythm. In older children, it is more likely to be truly paroxysmal, with episodes of varying duration and frequency.

Hypertension in Childhood—A Typical Example



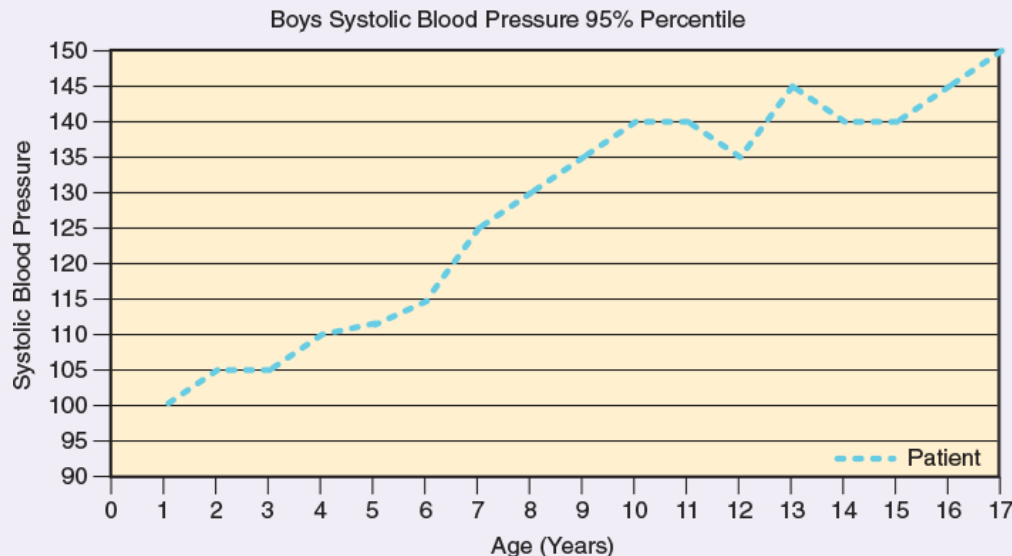

Hypertension can start in childhood.³⁰ Although elevated blood pressure in young children is more likely to have a renal, cardiac, or endocrine cause, older children and adolescents with hypertension are most likely to have primary or essential hypertension.

This child developed hypertension, and it “tracked” into adulthood. Children tend to remain in the same percentile for blood pressure as they grow. This tracking of blood pressure continues into adulthood, supporting the concept that adult essential hypertension often begins during childhood.

The consequences of untreated hypertension can be severe and include cardiac, renal, and visual sequelae.

Table 25-2. Common Skin Rashes and Skin Findings in Newborns and Infants



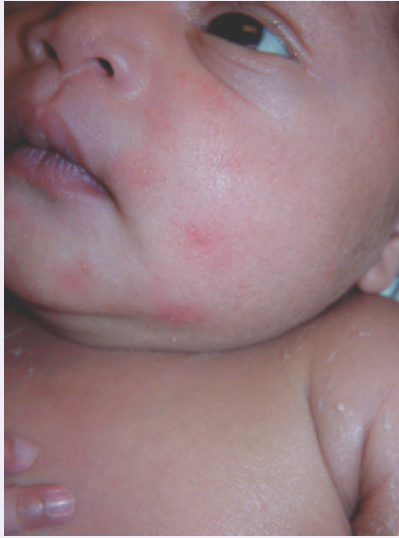

Erythema Toxicum

These common yellow or white pustules are surrounded by a red base.



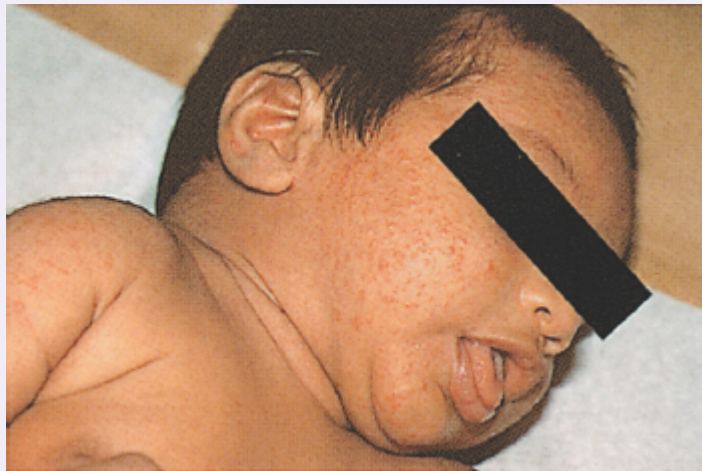

Neonatal Acne

Red pustules and papules are most prominent over the cheeks and nose of some normal newborns.



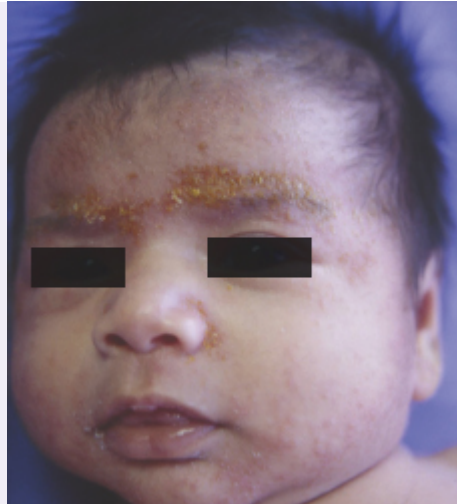

Seborrhea

The salmon red, scaly eruption often involves the face, neck, axilla, diaper area, and behind the ears.



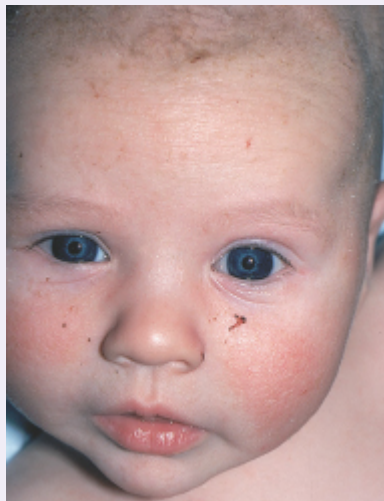

Atopic Dermatitis (Eczema)

Erythema, scaling, dry skin, and intense itching characterize this condition.



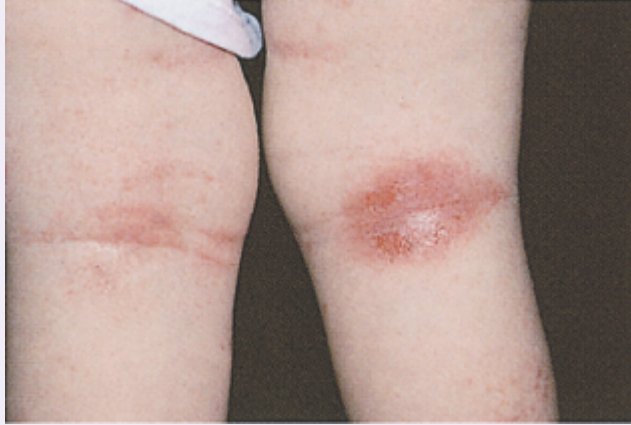

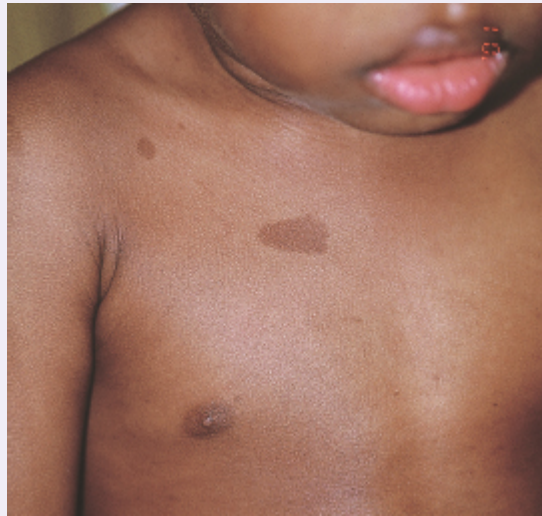

Neurofibromatosis

Characteristic features include more than 5 café-au-lait spots and axillary freckling. Later findings include neurofibromas and Lisch nodules (not shown).



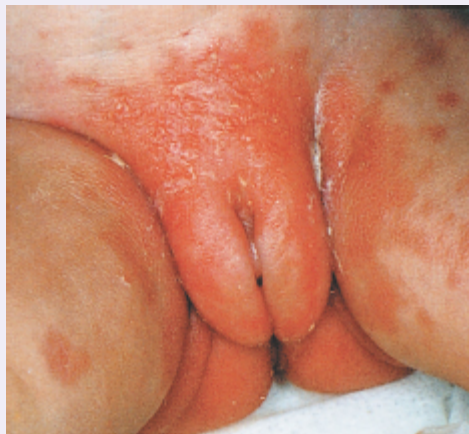

Candidal Diaper Dermatitis

This bright red rash involves the intertriginous folds, with small “satellite lesions” along the edges.



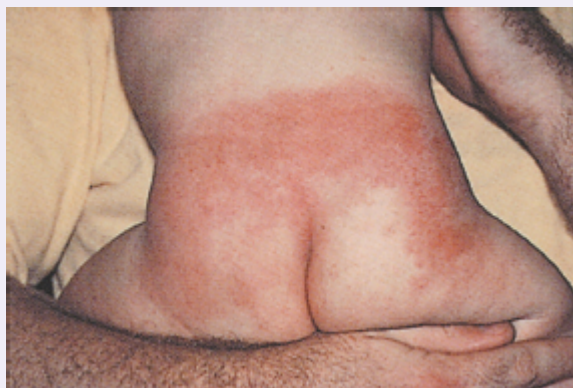

Contact Diaper Dermatitis

This irritant rash is secondary to diarrhea or irritation and is noted along contact areas (here, the area touching the diaper).



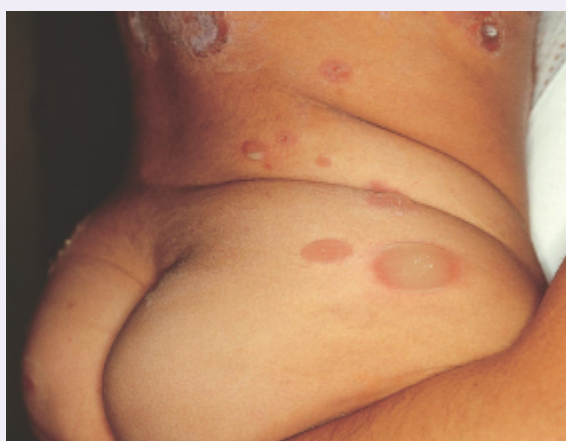

Impetigo

This infection is due to bacteria and can appear bullous or crusty and yellowed with some pus.

Source of photos: *Erythema Toxicum*—White AJ. *The Washington Manual of Pediatrics*, 2nd ed. Wolters Kluwer; 2017, Fig. 15-1; *Seborrhea*—Salimpour RR et al. *Photographic Atlas of Pediatric Disorders and Diagnosis*. Wolters Kluwer; 2014, Fig. 5-8a; *Atopic Dermatitis*—Lippincott's Nursing Advisor 2011. Wolters Kluwer; 2011, Fig. 48-1; and Goodheart HP, Gonzalez M. *Goodheart's Photoguide of Common Skin Disorders*, 2nd ed. Wolters Kluwer; 2003, Fig. 2-11.

Table 25-3. Warts, Lesions That Resemble Warts, and Other Raised Lesions



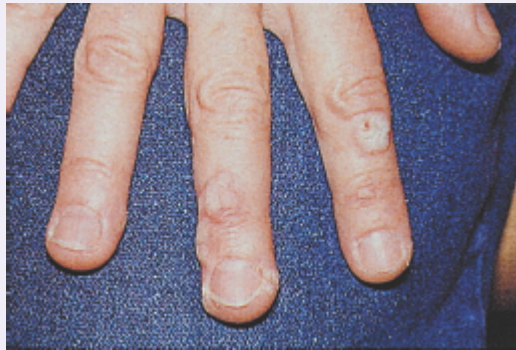

Verruca Vulgaris

Dry, rough warts on hands



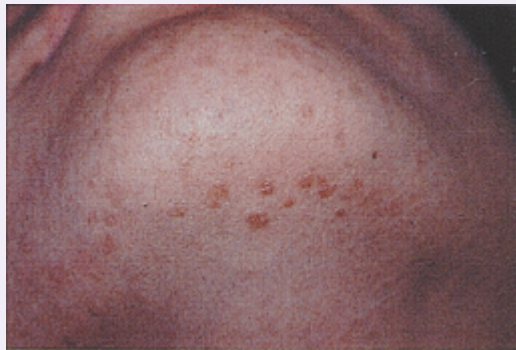

Verruca Plana

Small, flat warts



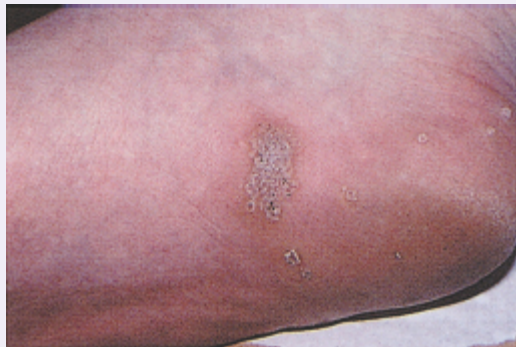

Plantar Warts

Tender warts on feet



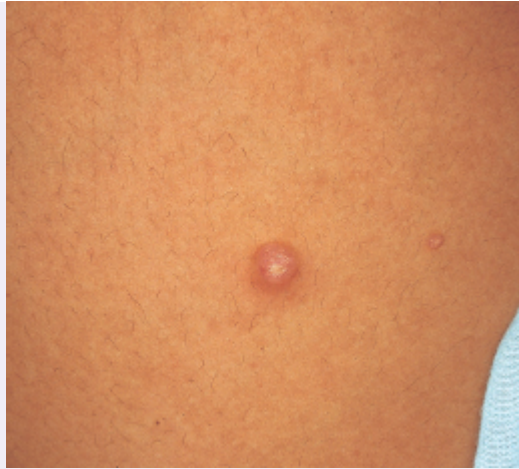

Molluscum Contagiosum

Dome-shaped, fleshy lesions with central umbilication.



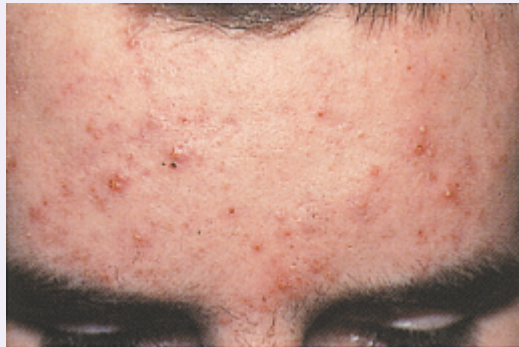

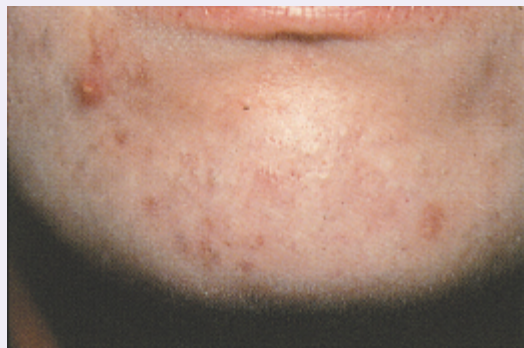

Adolescent Acne

Acne in adolescents involves open comedones (blackheads) and closed comedones (whiteheads) shown at the left, and inflamed pustules (right).

Source of photos: Molluscum Contagiosum—Fleisher GR et al. *Atlas of Pediatric Emergency Medicine*. Lippincott Williams & Wilkins; 2004, Fig. 6-25.

Table 25-4. Common Skin Lesions during Childhood



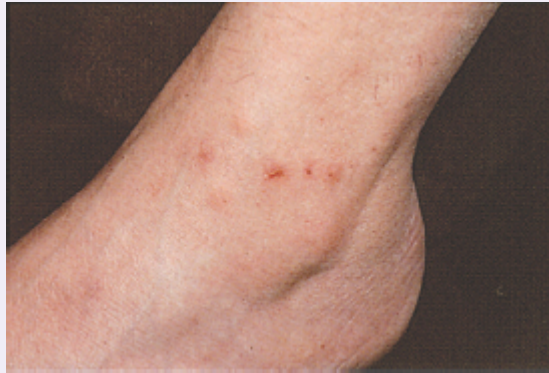

Insect Bites

Intensely pruritic, red, distinct papules characterize these lesions.



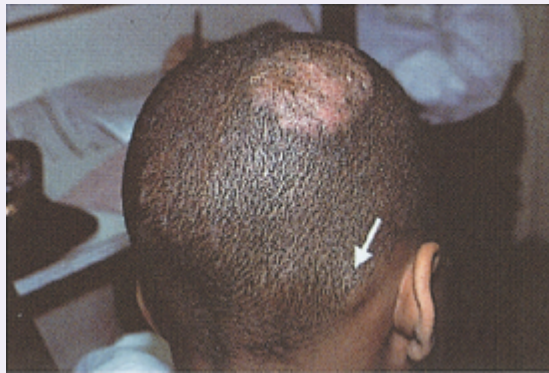

Tinea Capitis

Scaling, crusting, and hair loss are seen in the scalp, along with a painful plaque (kerion) and occipital lymph node (*arrow*).



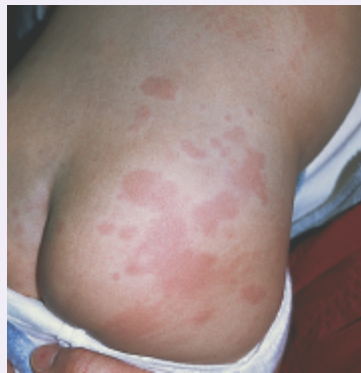

Urticaria (Hives)

This pruritic, allergic sensitivity reaction changes shape quickly.



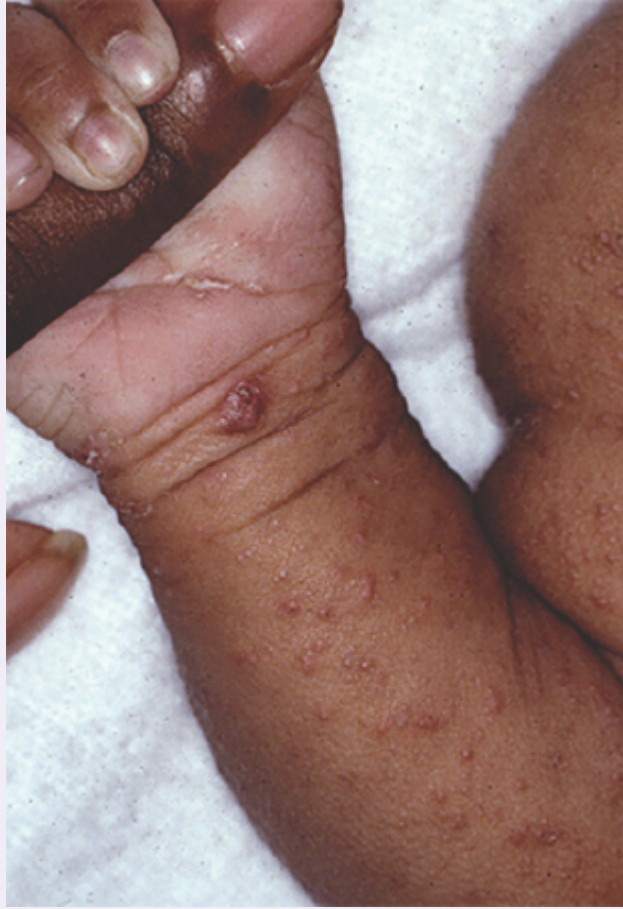

Scabies

Intensely itchy papules and vesicles, sometimes burrows, most often on extremities.



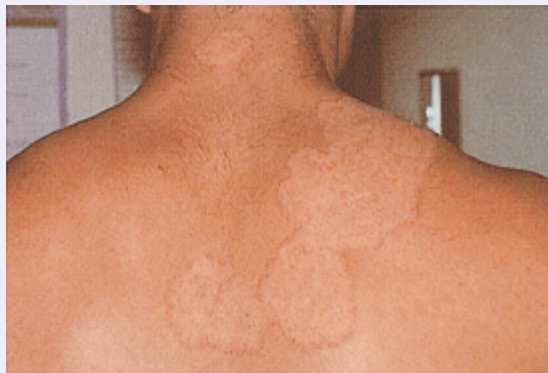

Tinea Corporis

This annular lesion has central clearing and papules along the border.



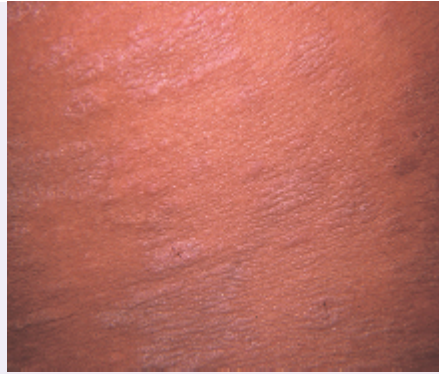

Pityriasis Rosea

Oval lesions on trunk, in older children, often in a Christmas tree pattern, sometimes a herald patch (a large patch that appears first).

Source of *Bites*, *Tinea Capitis*, and *Tinea Corporis* photos—Goodheart HP, Gonzalez ME. *Goodheart's Photoguide to Common Pediatric and Adult Skin Disorders*. 4th ed. Wolters Kluwer; 2016, Figs. 9-11, [18-8](#), and 29-2; *Urticaria*—Chung EK et al. *Visual Diagnosis and Treatment in Pediatrics*. 3rd ed. Wolters Kluwer; 2015, Fig. 64-1; *Scabies*—Courtesy of Ronald W. Cotliar, MD; *Pityriasis Rosea*—Fleisher GR et al. *Atlas of Pediatric Emergency Medicine*. Lippincott Williams & Wilkins; 2004, Fig. 6-23b.

Table 25-5. Abnormalities of the Head



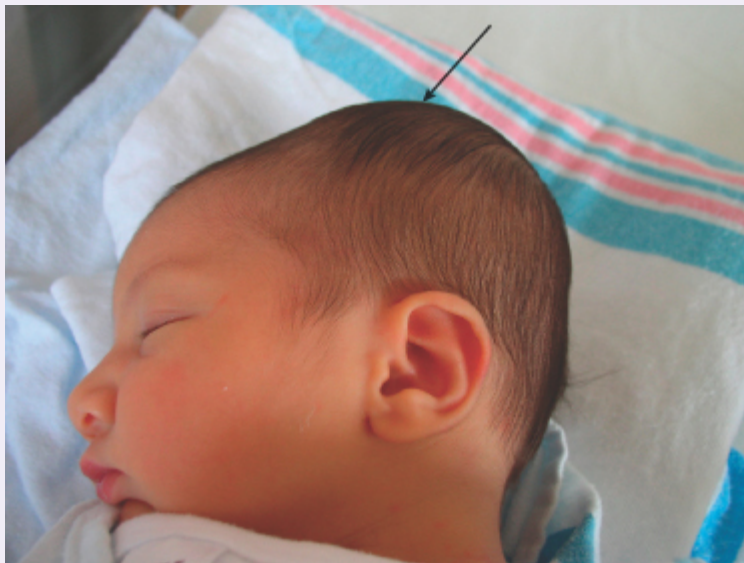

Cephalohematoma

Although not present at birth, cephalohematomas appear within the first 24 hours from subperiosteal hemorrhage involving the outer table of one of the cranial bones. The swelling, shown at the *arrow*, does not extend across a suture though it is occasionally bilateral following a difficult birth. The swelling is initially soft, then develops a raised bony margin within a few days from calcium deposits at the edge of the periosteum. It tends to resolve within several weeks.



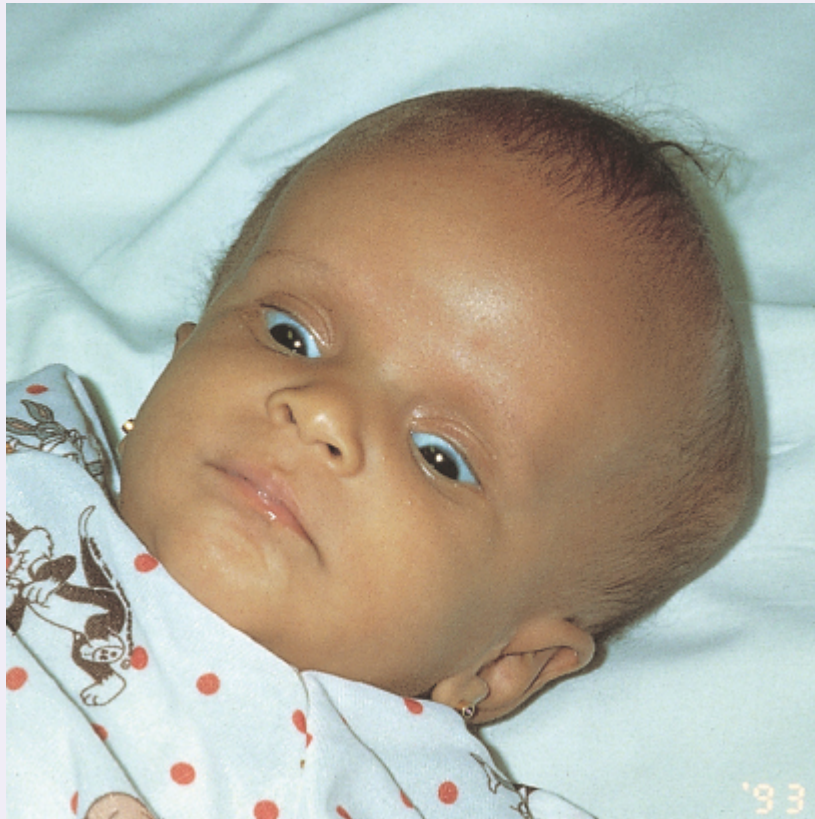

Hydrocephalus

In hydrocephaly, the anterior fontanelle is bulging, and the eyes may be deviated downward revealing the upper sclerae and creating the *setting sun* sign, as shown on the left.



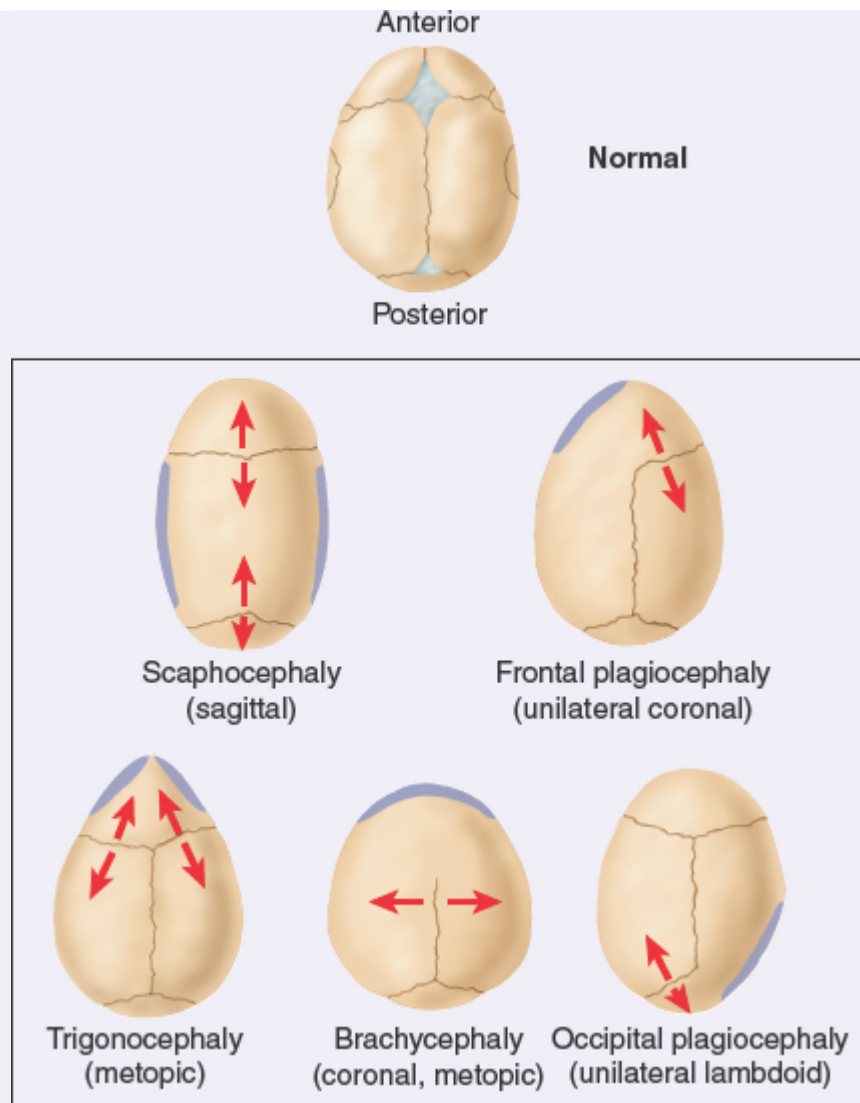

Craniosynostosis

Craniosynostosis is a condition of premature closure of one or more sutures of the skull. This results in an abnormal growth and shape of the skull because growth will occur across sutures that are not affected but not across sutures that are affected.

The figures demonstrate different skull shapes associated with the various types of craniosynostosis. The prematurely closed suture line is noted by the absence of a suture line in each figure. Scaphocephaly and frontal plagiocephaly are the most common forms of craniosynostosis. The *blue shading* shows areas of maximal flattening. The *red arrows* show the direction of continued growth across the sutures, which is normal.

Source of photos: *Cephalohematoma*—Chung EK et al. *Visual Diagnosis and Treatment in Pediatrics*. 3rd ed. Wolters Kluwer; 2015, [Fig. 2-6](#); *Hydrocephalus*—Fleisher GR et al. *Atlas of Pediatric Emergency Medicine*. Lippincott Williams & Wilkins; 2004, Fig. 14.4.

Table 25-6. Diagnostic Facies in Infancy and Childhood

Fetal Alcohol Syndrome



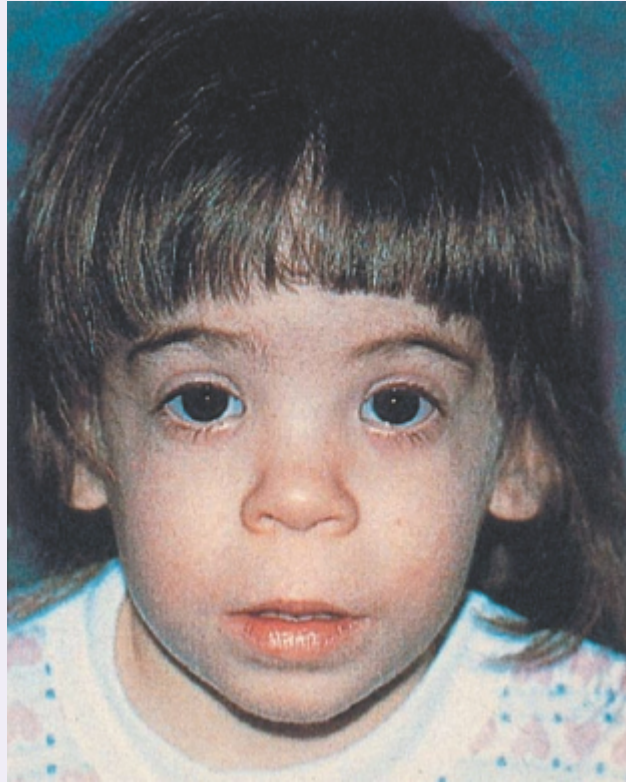

Babies born to women with chronic alcoholism are at increased risk for growth deficiency, microcephaly, and intellectual disability. Facial characteristics include short palpebral fissures, a wide and flattened philtrum (the vertical groove in the midline of the upper lip), and thin lips.

Congenital Syphilis



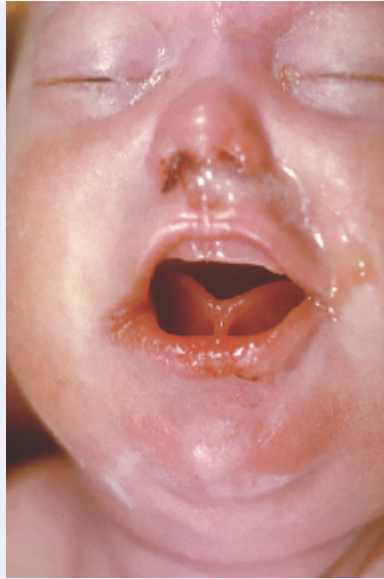

In utero infection by *Treponema pallidum* usually occurs after the 16th week of gestation and affects virtually all fetal organs. If it is not treated, the mortality rate is quite high. Signs of illness appear in survivors within the first month of life. Facial stigmata often include bulging of the frontal bones and nasal bridge depression (*saddle nose*), both from periostitis; rhinitis from weeping nasal mucosal lesions (*snuffles*); and a circumoral rash. Mucocutaneous inflammation and fissuring of the mouth and lips (*rhagades*), not shown here, may also occur as stigmata of congenital syphilis, as may craniotabes tibial periostitis (*saber shins*) and dental dysplasia (*Hutchinson teeth*—see p. 437).

Congenital Hypothyroidism



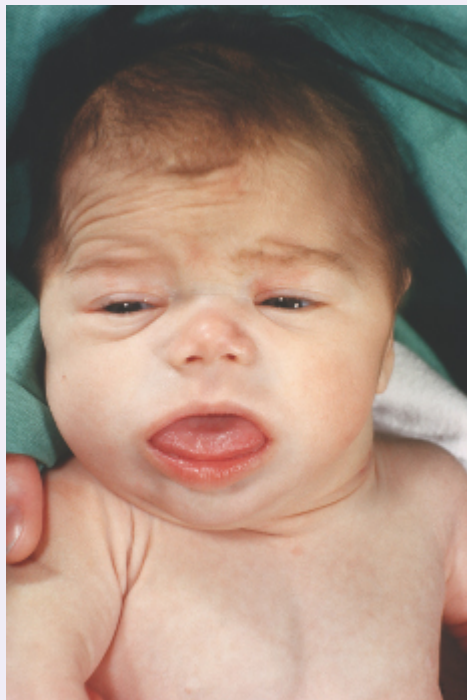

The child with congenital hypothyroidism has coarse facial features, a low-set hair line, sparse eyebrows, and an enlarged tongue. Associated features include a hoarse cry, umbilical hernia, dry and cold extremities, myxedema, mottled skin, and intellectual disability. Since most infants with congenital hypothyroidism have no physical stigmata, the United States and many other nations screen all newborns for congenital hypothyroidism.

Facial Nerve Palsy



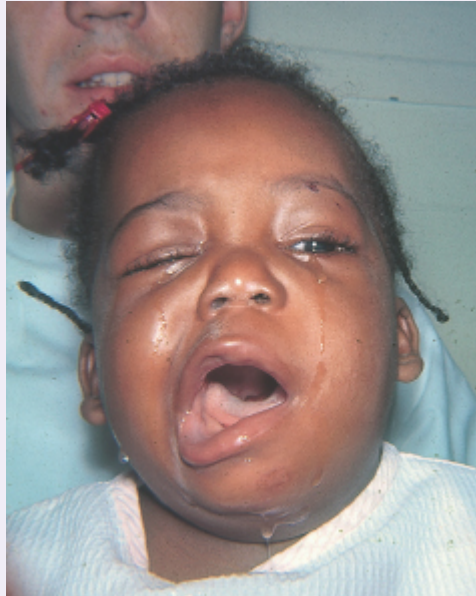

Peripheral (lower motor neuron) paralysis of the facial nerve may be from (1) an injury to the nerve from pressure during labor and birth, (2) inflammation of the middle ear branch of the nerve during episodes of acute or chronic otitis media, or (3) unknown causes (Bell palsy). The nasolabial fold on the affected left side is flattened, and the eye does not close. This is accentuated during crying, as shown here. Full recovery occurs in most children.

Down Syndrome



The child with Down syndrome (trisomy 21) usually has a small, rounded head, a flattened nasal bridge, oblique palpebral fissures, prominent epicanthal folds, small, low-set, shell-like ears, and a relatively large tongue. Associated features include generalized hypotonia, transverse palmar creases, shortening and incurving of the fifth fingers (*clinodactyly*), Brushfield spots (see p. 1069), and mild to moderate cognitive impairment.

Perennial Allergic Rhinitis



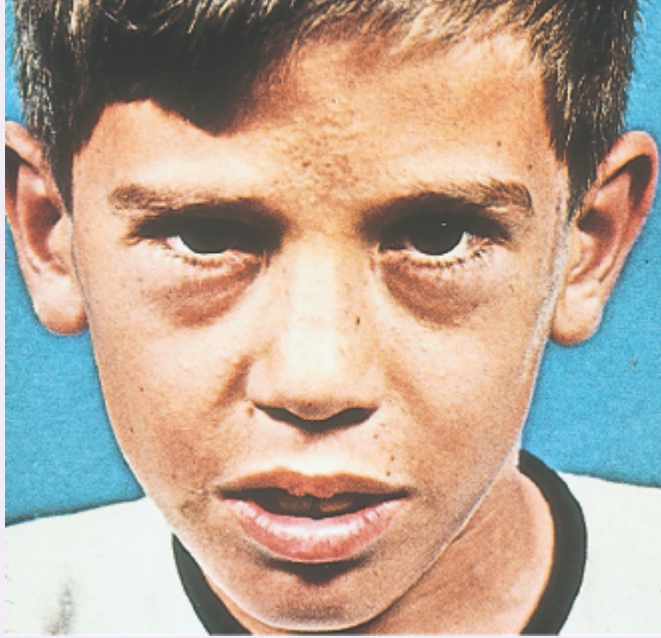

The child suffering from perennial allergic rhinitis has an open mouth (cannot breathe through the nose) and edema and discoloration of the lower orbitopalpebral grooves ("allergic shiners"). Such a child is often seen to push the nose upward and backward with a hand ("allergic salute") and to grimace (wrinkle the nose and mouth) to relieve nasal itching and obstruction.

Nonaccidental Trauma



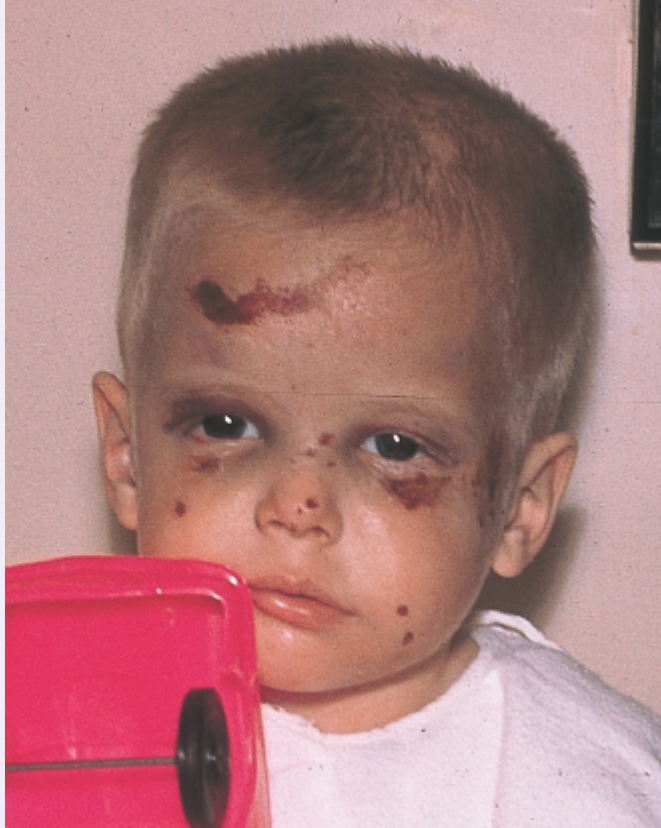

The child who has been physically abused may have *old and fresh bruises* on the head and face. Other stigmata include bruises in areas (axilla and groin) not usually subject to injury rather than the bony prominences; x-ray evidence of fractures of the skull, ribs, and long bones in various stages of healing; and skin lesions that are morphologically similar to implements used to inflict trauma (hand, belt buckle, strap, rope, coat hanger, or lighted cigarette).

Hyperthyroidism



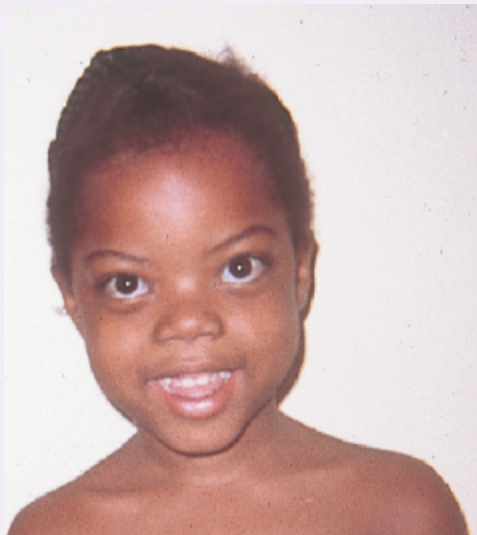

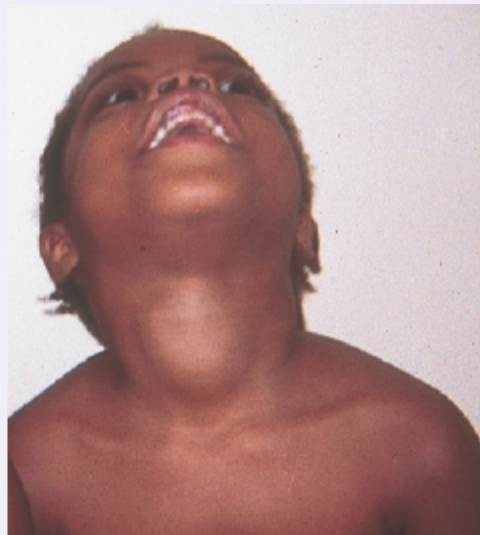

Thyrotoxicosis (*Graves disease*) occurs in approximately 2 per 1,000 children younger than 10 years. Affected children exhibit tachycardia, hypermetabolism, and accelerated linear growth. Facial characteristics shown in this 6-year-old girl are “staring” eyes (not true exophthalmos, which is rare in children) and an enlarged thyroid gland (*goiter*).

Table 25-7. Abnormalities of the Eyes, Ears, and Mouth



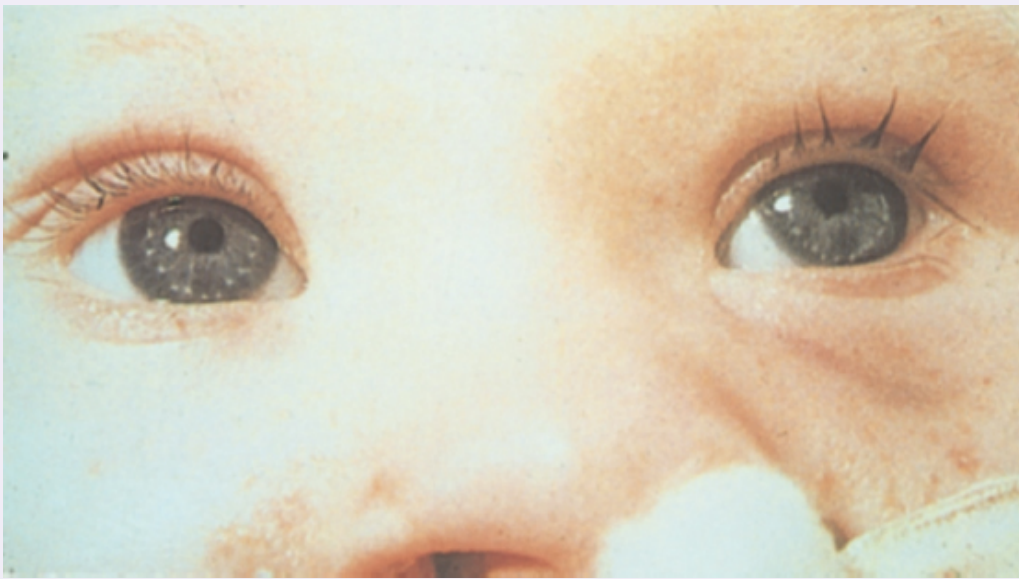

Brushfield Spots

These abnormal speckling spots on the iris suggest Down syndrome.



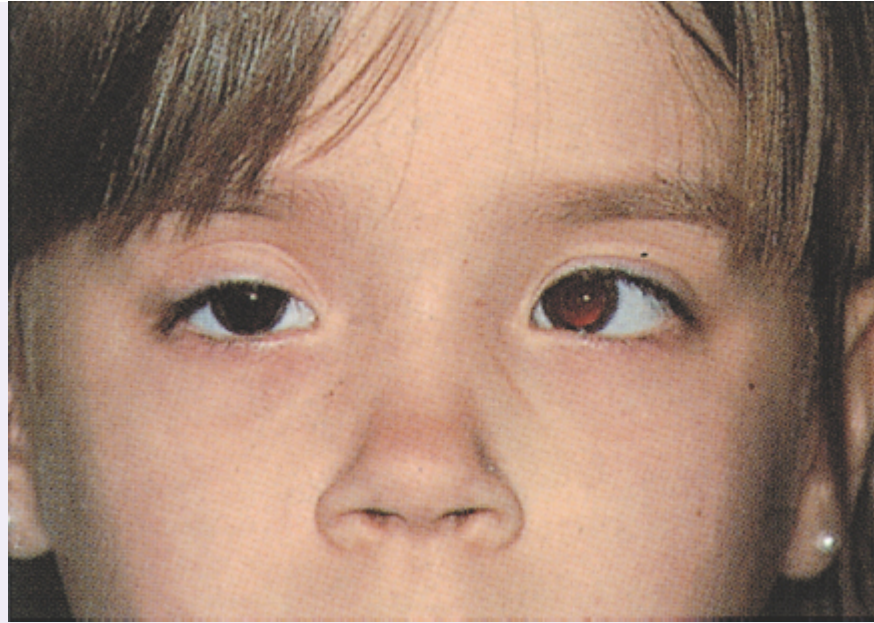

Strabismus

Strabismus, or misalignment of the eyes, can lead to visual impairment. Esotropia, shown here, is an inward deviation.



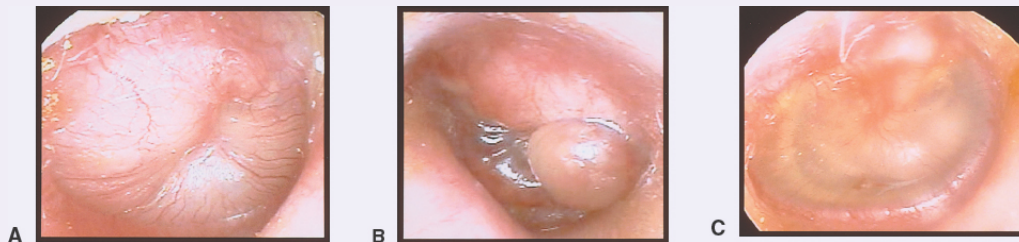

Otitis Media

Otitis media is one of the most common conditions in young children. The spectrum of otitis media is shown here. **A:** Typical acute otitis media with a red, distorted, bulging tympanic membrane in a highly symptomatic child. **B:** Acute otitis media with bullae formation and fluid visible behind the tympanic membrane. **C:** Otitis media with effusion, showing a yellowish fluid behind a retracted and thickened tympanic membrane. Often you can no longer visualize the normal landmarks such as the light reflex and handle of the malleus.



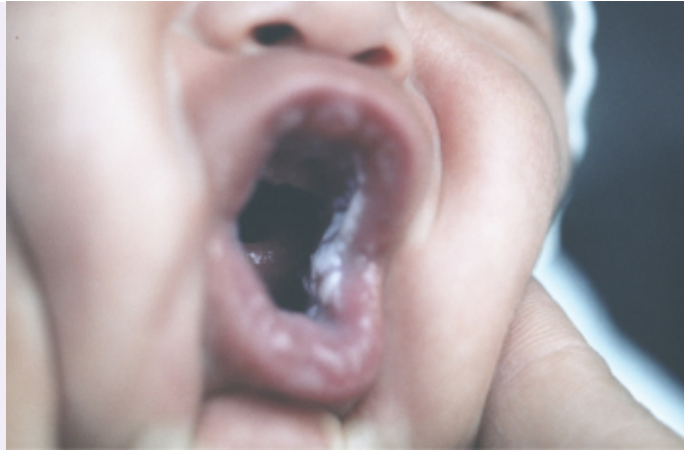

Oral Candidiasis (“Thrush”)

This infection is common in infants. The white plaques do not rub off.



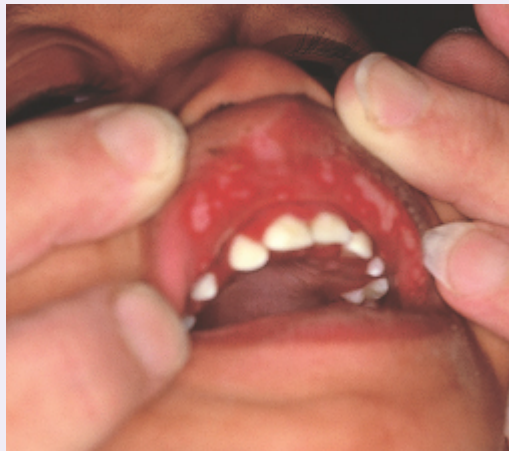

Herpetic Stomatitis

Tender ulcerations on the oral mucosa are surrounded by erythema.

Source of photos: *Otitis Media*—Courtesy of Alejandro Hoberman, Children’s Hospital of Pittsburgh, University of Pittsburgh; *Thrush*—Salimpour RR et al. *Photographic Atlas of Pediatric Disorders and Diagnosis*. Wolters Kluwer; 2014, UNImage13C; *Herpetic Stomatitis*—Fleisher GR et al. *Atlas of Pediatric Emergency Medicine*. Lippincott Williams & Wilkins; 2004, [Fig. 11-7b](#).

Table 25-8. Abnormal Infant Cries (If Persistent)

Type	Possible Abnormality
Shrill or high-pitched	Increased intracranial pressure. Also, in a newborn born to a

	mother with an addiction to narcotics.
Hoarse	Hypocalcemic tetany, congenital hypothyroidism, or unilateral vocal cord weakness.
Continuous inspiratory and expiratory stridor	Upper airway obstruction from various lesions (e.g., a polyp or hemangioma), a relatively small larynx (<i>infantile laryngeal stridor</i>), a delay in the development of the cartilage in the tracheal rings (<i>tracheomalacia</i>), or bilateral vocal cord paralysis.
Absence of cry	Severe illness, or glottis web.

Table 25-9. Abnormalities of the Teeth, Pharynx, and Neck



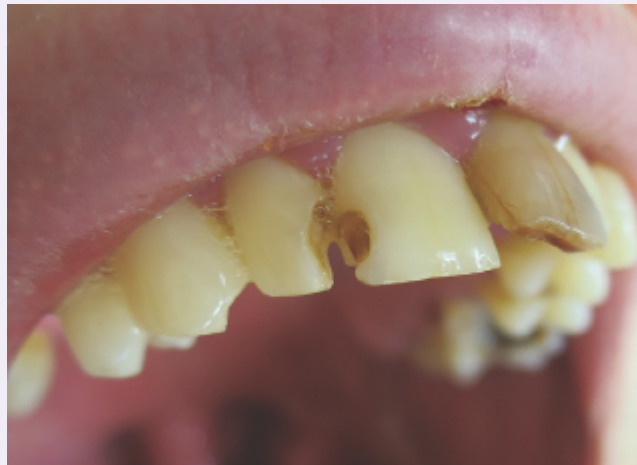

Dental Caries (Early Childhood Caries, or ECC)



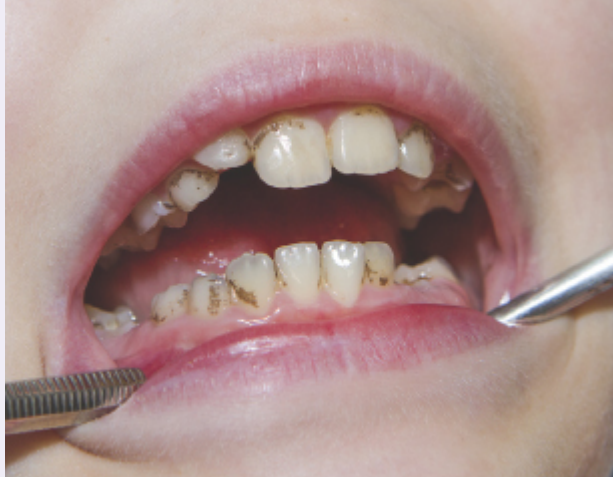

Severe early childhood caries

Dental Caries

Dental caries is a major global health and pediatric problem. White spots on the teeth often reflect early caries. The photographs to the left show different characteristics of caries.



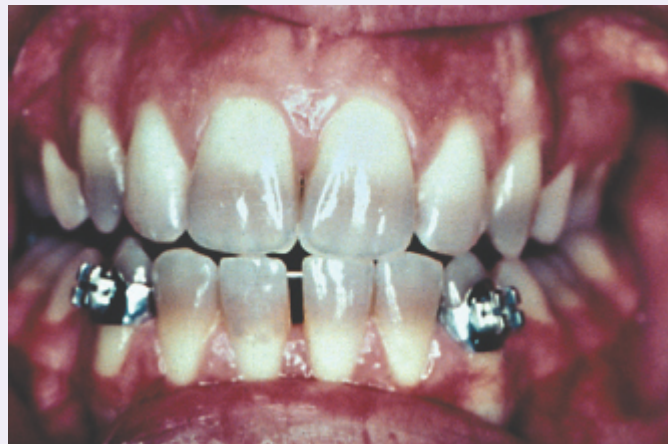

Staining of the Teeth

Various causes can lead to staining of the teeth of children, including intrinsic stains such as tetracycline (*left*) or extrinsic stains such as poor oral hygiene (cariou lesions shown in previous figures). Extrinsic stains can be removed.



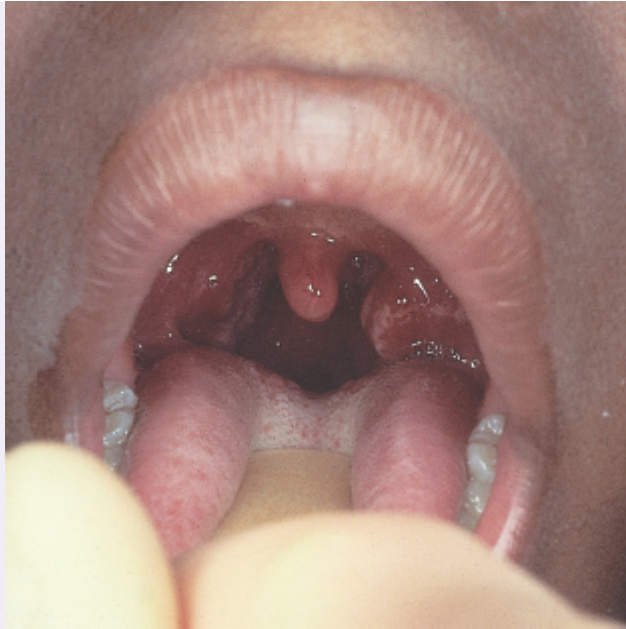

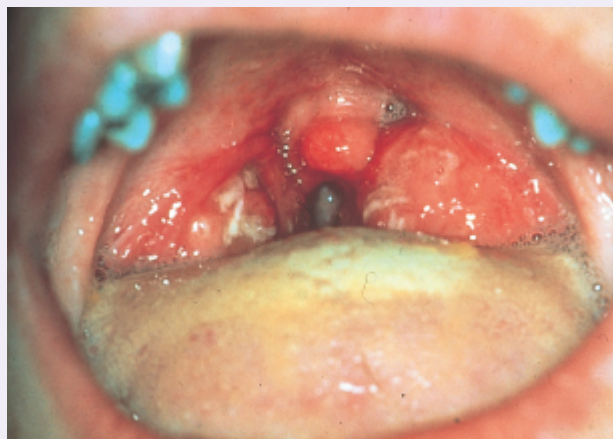

Streptococcal Pharyngitis (“Strep Throat”)

This common childhood infection has a classic presentation of erythema of the posterior pharynx and palatal petechiae. A foul-smelling exudate is also commonly noted.



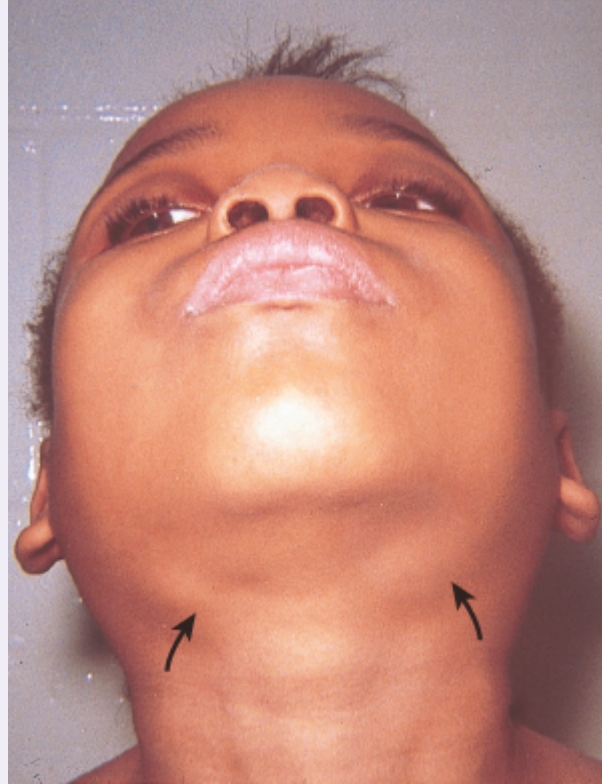

Lymphadenopathy

Enlarged and tender cervical lymph nodes are common in children. The most likely causes are viral and bacterial infections. Lymph node enlargement can be bilateral, as shown in the figure to the left.

Source of photos: *Dental Caries*—From Sherman S et al. *Atlas of Clinical Emergency Medicine*. Wolters Kluwer; 2016, Fig. 5-6; *Staining of the Teeth*—Used with permission from Shutterstock. By Maliutina Anna.

Table 25-10. Cyanosis in Children

It is important to recognize cyanosis. The best location to examine is the mucous membranes. Cyanosis is a “raspberry” color, whereas normal mucous membranes should have a “strawberry” color. Try to identify the cyanosis in these photographs before reading the captions.



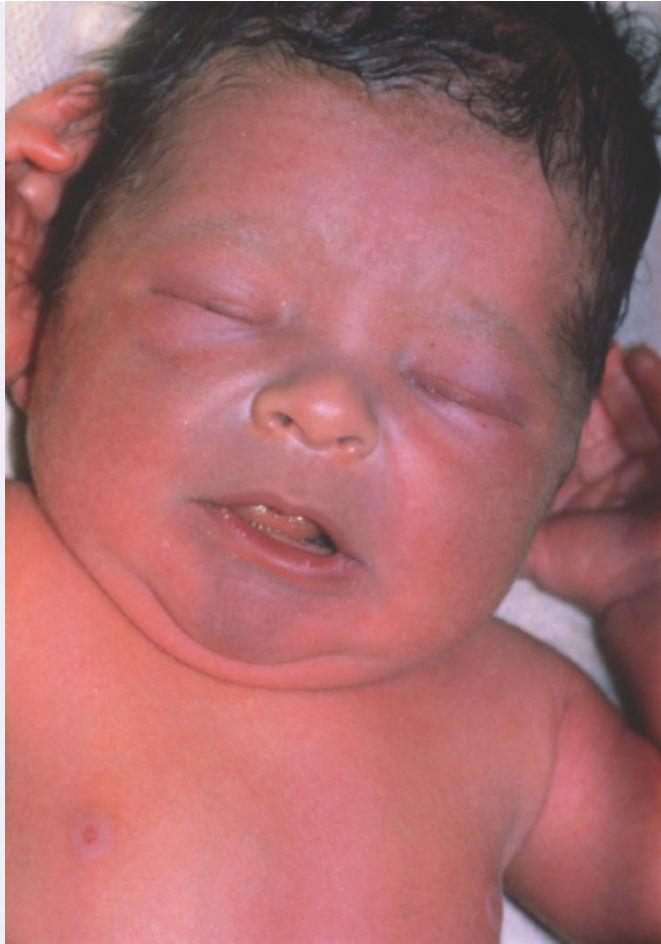

Generalized Cyanosis

This baby has total anomalous pulmonary venous return and an oxygen saturation level of 80%.



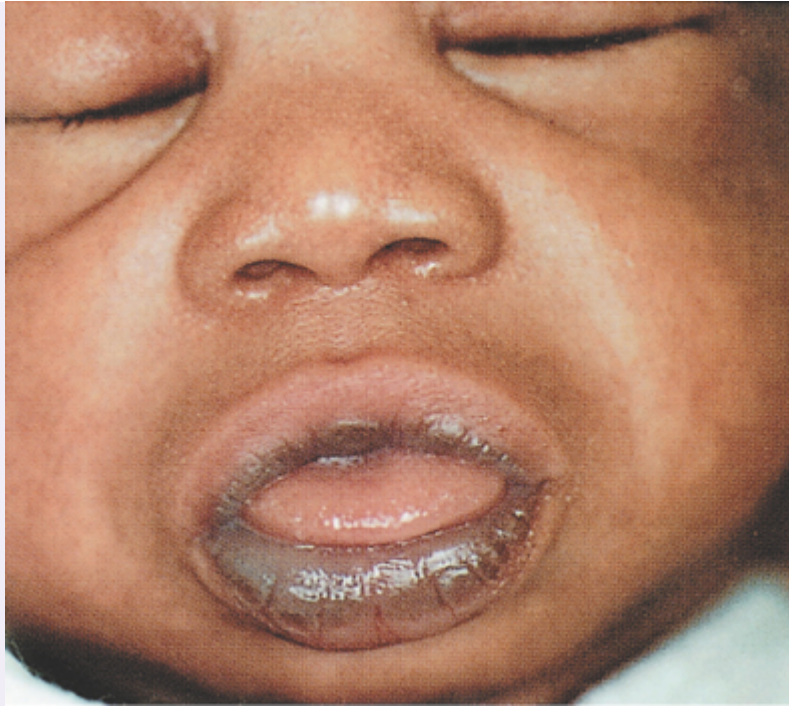

Bluish Lips, Giving Appearance of Cyanosis

Normal pigment deposition in the vermilion border of the lips gives them a bluish hue, but the mucous membranes are pink.



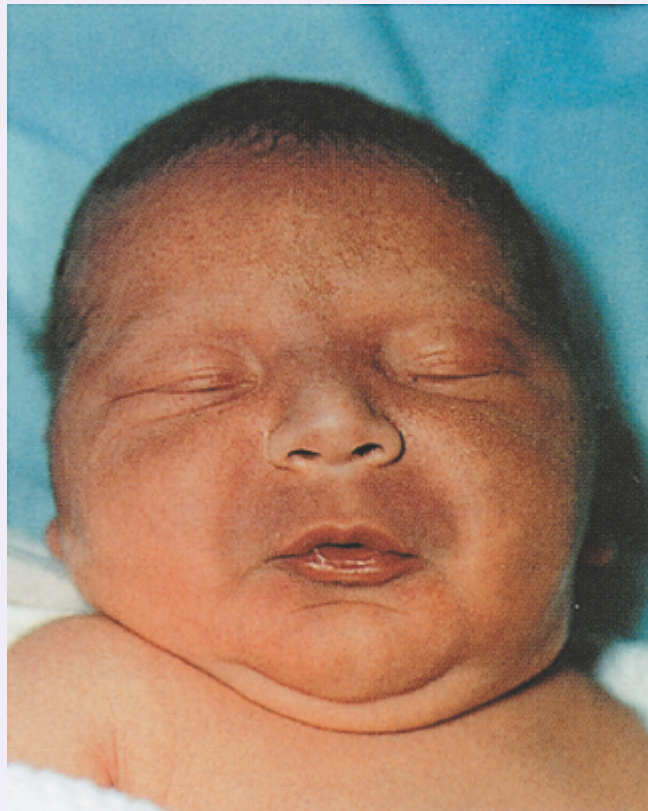

Perioral Cyanosis

This baby has mild cyanosis above the lips, but the mucous membranes remain pink.



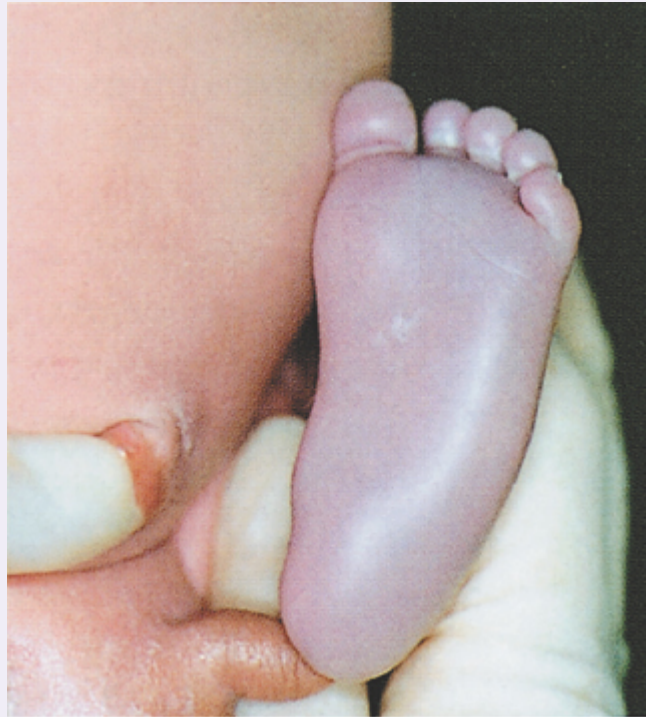

Acrocyanosis

This commonly appears on the feet and hands of babies shortly after birth. This infant is a 32-week-old newborn. Acrocyanosis does not reflect cardiac disease.

Source of photos (except *Generalized Cyanosis*): Fletcher M. *Physical Diagnosis in Neonatology*. Lippincott-Raven; 1998.

Table 25-11. Congenital Heart Murmurs

Some heart murmurs reflect underlying heart disease. If you understand their physiologic causes, you will more readily be able to identify and distinguish them from innocent heart murmurs. Obstructive lesions result when blood flows through under-sized valves or narrowed vessels. Because this problem does not depend on the drop in pulmonary vascular resistance following birth, these murmurs are audible at birth. Defects with left-to-right shunts, on the other hand, depend on the drop in pulmonary vascular resistance that occurs shortly after birth. High-pressured shunts such as ventricular septal defect, patent ductus arteriosus, and persistent truncus arteriosus may not be heard until 1 week or more after birth; the murmur gets louder as peripheral vascular resistance drops. Low-pressured left-to-right shunts, such as atrial septal defects, may not be heard until age 1 year or more. Many children with congenital cardiac defects have combinations of defects or variations of abnormalities, so findings on cardiac examination may not follow these

classic patterns. This table shows a limited selection of the more common murmurs, starting with murmurs that appear in the newborn period.

Congenital Defect and Mechanism

Characteristics of the Murmur

Associated Findings

Pulmonary Valve Stenosis

Usually a normal valve annulus with fusion of some or most of the valve leaflets, restricting flow across the valve



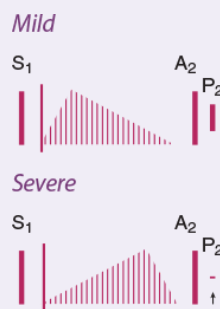

Location. Upper left sternal border

Radiation. In mild degrees of stenosis, the murmur may be heard over the course of the pulmonary arteries in the lung fields

Intensity. Increases in intensity and duration as the degree of obstruction increases

Quality. Ejection, peaking later in systole as the obstruction increases

Usually a prominent ejection click in early systole

Pulmonary component of the second sound at the base (P_2) becomes delayed and softer, disappearing as obstruction increases. Inspiration may increase murmur; expiration may increase click.

Growth is usually normal.

Newborns with severe stenosis may be cyanotic from right-to-left atrial shunting and rapidly develop heart failure as the ductus arteriosus closes.

Aortic Valve Stenosis

Usually a bicuspid valve with progressive obstruction, but may occur as a result of a dysplastic valve or damage from rheumatic fever or degenerative disease



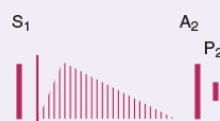

Location. Midsternum, upper right sternal border

Radiation. To the carotid arteries and suprasternal notch; may also be a thrill

Intensity. Varies, louder with increasingly severe obstruction

Quality. An ejection, often harsh, systolic murmur

May be an associated ejection click

The aortic closure sound may be increased in intensity. There may be a diastolic murmur of aortic valve regurgitation (not shown in the diagram). Newborns with severe stenosis may have weak or absent pulses and severe heart failure. May not be audible until adulthood even though the valve is congenitally abnormal

Tetralogy of Fallot

Complex defect with ventricular septal defect, infundibular and usually

General. Variable cyanosis, increasing with activity

Normal pulses

The pulmonary closure sound is usually not heard.

valvular right ventricular outflow obstruction, malrotation of the aorta, and right-to-left shunting at ventricular septal level

With Pulmonic Stenosis



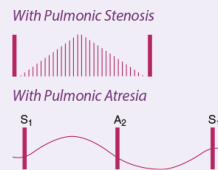

Location. Mid-to-upper left sternal border. If pulmonary atresia, the continuous murmur of ductus arteriosus flow at upper left sternal border or in the back.

Radiation. Little, to upper left sternal border, occasionally to lung fields

Intensity. Usually grade III–IV

Quality. Systolic ejection murmur

May have abrupt hypercyanotic spells with sudden increase in cyanosis, air hunger, altered level of awareness

Failure to gain weight with persistent and increasingly severe cyanosis

Long-term persistence of cyanosis accompanied by clubbing of fingers and toes

Persistent hypoxemia leads to polycythemia, which will accentuate the cyanosis.

Transposition of the Great Arteries

A severe defect with failure of rotation of the great vessels, leaving the aorta to arise from the right ventricle and the pulmonary artery from the left ventricle

General. Intense generalized cyanosis

Location. No characteristic murmur. If present, it may reflect an associated defect such as ventricular septal defect (VSD).

Radiation and Quality. Depends on associated abnormalities

Single loud second sound of the anterior aortic valve

Frequent rapid development of heart failure

Frequent associated defects as described at the left

Ventricular Septal Defect

Blood going from a high-pressure left ventricle through a defect in the septum to the lower-pressure right ventricle creates turbulence, usually throughout systole.

Small to Moderate



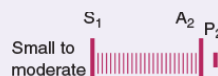

Location. Lower left sternal border

Radiation. Little

Intensity. Variable, only partially determined by the size of the shunt. Small shunts with a high-pressure gradient may have very loud murmurs. Large defects with elevated pulmonary vascular resistance may have no murmur. Grade II–IV/VI with a thrill if grade IV/VI or higher.

Quality. Pansystolic, usually harsh, may obscure S₁ and S₂ if loud enough

With large shunts, there may be a low-pitched middiastolic murmur of relative mitral stenosis at the apex.

As pulmonary artery pressure increases, the pulmonic component of the second sounds at the base increases in intensity. When pulmonary artery pressure equals aortic pressure there may be no murmur and P₂ will be very loud.

In low-volume shunts, growth is normal.

In larger shunts, heart failure may occur by 6–8 weeks;

poor weight gain, poor feeding.

Associated defects are frequent.

Patent Ductus Arteriosus

Continuous flow from aorta to pulmonary artery throughout the cardiac cycle when ductus arteriosus does not close after birth

Small to Moderate



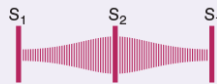

Location. Upper left sternal border and to left

Radiation. Sometimes to the back

Intensity. Varies depending on size of the shunt, usually grade II–III/VI.

Quality. A rather hollow, sometimes machinery-like murmur that is continuous throughout the cardiac cycle, although occasionally almost inaudible in late diastole, uninterrupted by the heart sounds, louder in systole

Full to bounding pulses

Noticed at birth in the premature infant who may have bounding pulses, a hyperdynamic precordium, and an atypical murmur

Noticed later in the full-term infant as pulmonary vascular resistance falls

May develop heart failure at 4–6 weeks if large shunt

Poor weight gain related to size of shunt

Pulmonary hypertension affects murmur as above.

Atrial Septal Defect

Left-to-right shunt through an opening in the atrial septum, possible at various levels



Location. Upper left sternal border

Radiation. To the back

Intensity. Variable, usually grade II–III/VI

Quality. Ejection but without the harsh quality

Widely split second sounds throughout all phases of respiration, normal intensity

Usually not heard until after age of 1 year

Gradual decrease in weight gain as shunt increases

Decreased exercise tolerance, subtle, not dramatic

Heart failure is rare.

Table 25-12. Physical Signs of Sexual Abuse

Possible Indications

1. Marked and immediate dilatation of the anus in knee–chest position, with no constipation, stool in the vault, or neurologic disorders
2. Hymenal notch or cleft that extends >50% of the inferior hymenal rim (confirmed in knee–chest position)

3. Condyloma acuminata in a child older than 3 years
4. Bruising, abrasions, lacerations, or bite marks of labia or perihymenal tissue
5. Herpes of the anogenital area beyond the neonatal period
6. Purulent or malodorous vaginal discharge in a young girl (culture and view all discharges under a microscope for evidence of a sexually transmitted infection)

Strong Indications

1. Lacerations, ecchymoses, and newly healed scars of the hymen or the posterior fourchette
2. No hymenal tissue from 3 o'clock to 9 o'clock (confirmed in various positions)
3. Healed hymenal transections especially between 3 and 9 o'clock (complete cleft)
4. Perianal lacerations extending to external sphincter

A child with concerning physical signs must be evaluated by a sexual abuse expert for a complete history and sexual abuse examination.

Any physical sign must be evaluated in light of the entire history, other parts of the physical examination, and laboratory data.



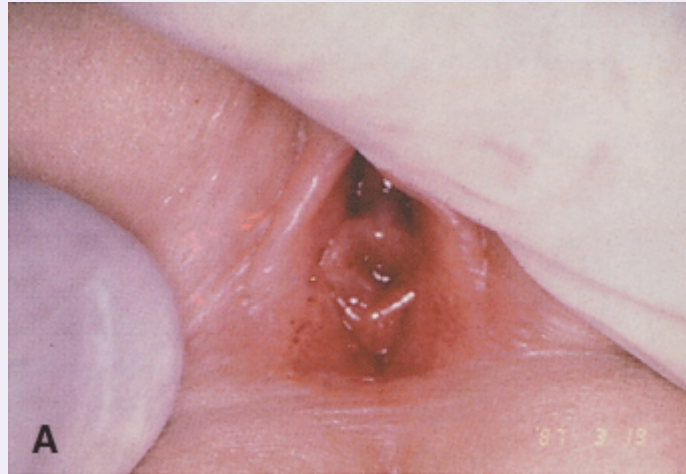

Acute hemorrhage and ecchymoses of tissues (10-month-old)



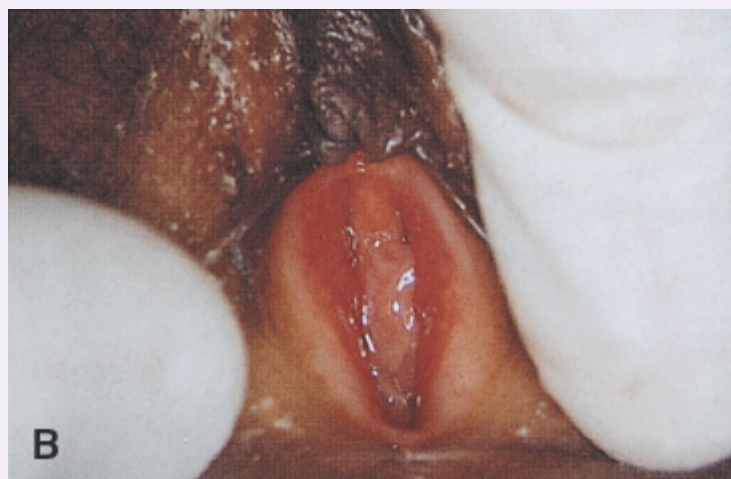

Erythema and superficial abrasions to the labia minora (5-year-old)



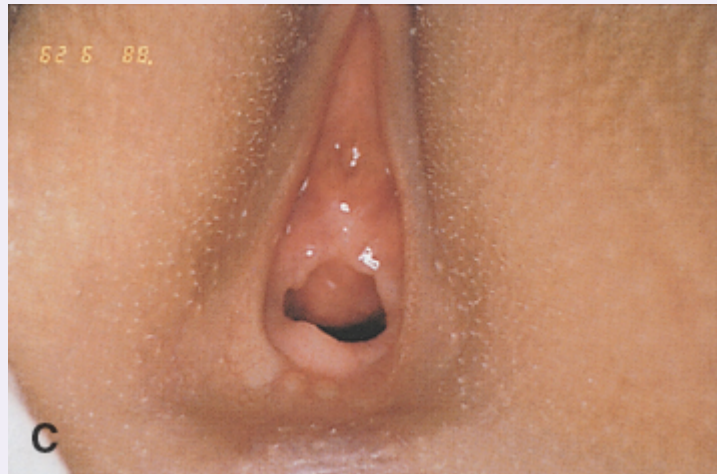

Healed interruption of hymenal membrane at 9 o'clock (4-year-old)



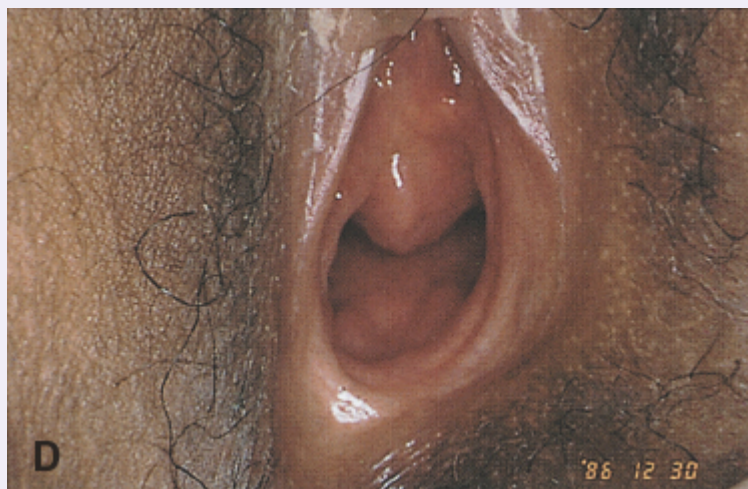

Narrowed posterior ring continuous with floor of vagina (12-year-old)



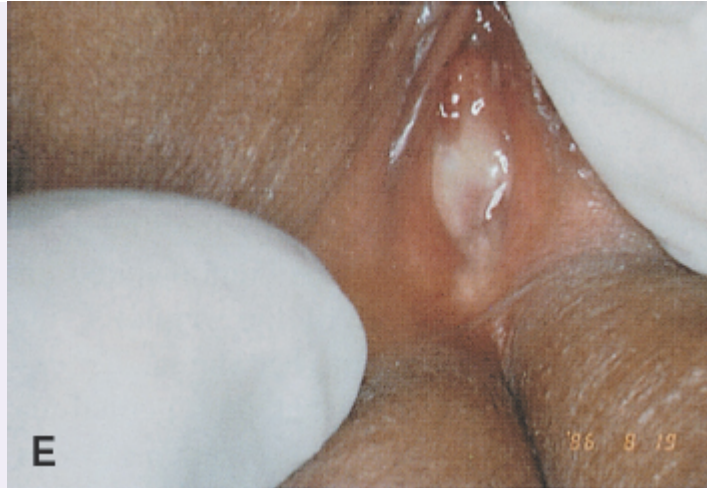

Copious vaginal discharge and erythema (9-year-old)



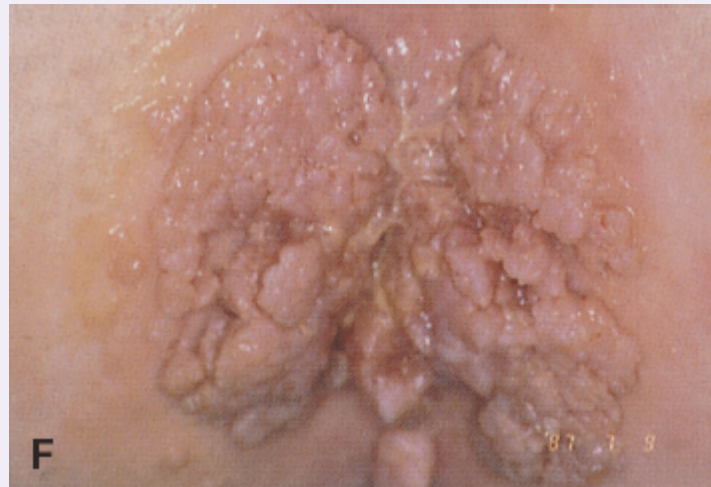

Extensive condylomata around the anus (2-year-old)

Source: Reece R, Ludwig S, eds. *Child Abuse Medical Diagnosis and Management*. 2nd ed. Lippincott Williams & Wilkins; 2001.

Table 25-13. Common Abnormalities in the Male Genitourinary System



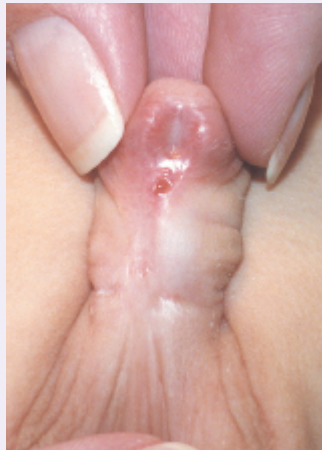

Hypospadias

Hypospadias is the most common congenital penile abnormality. The urethral meatus opens abnormally on the ventral surface of the penis. One form is shown above; more severe forms involve openings on the lower shaft or scrotum.



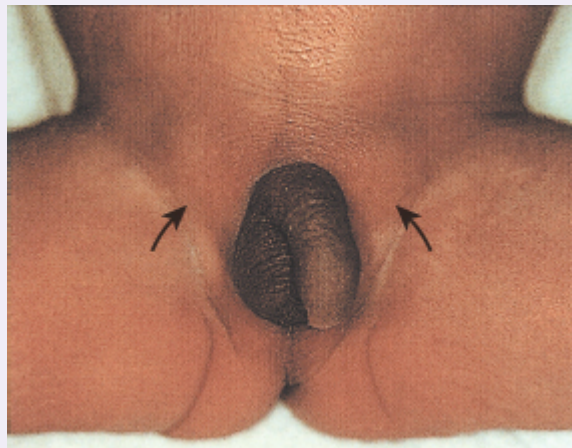

Undescended Testicle

You should distinguish between undescended testes, shown above (with testes in the inguinal canals—see *arrows*), from highly retractile testes from an active cremasteric reflex.

Sources of photos: *Hypospadias*—Courtesy of Warren Snodgrass, MD, Hypospadias Specialty Center; *Undescended Testicle*—Fletcher M. *Physical Diagnosis in Neonatology*. Lippincott-Raven; 1998.

Table 25-14. Common Musculoskeletal Findings in Young Children



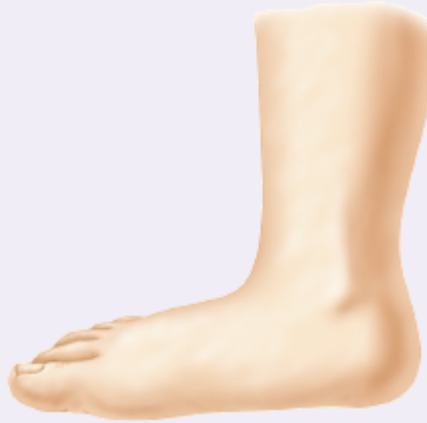

Flat feet or *pes planus* from laxity of the soft tissue structures of the foot



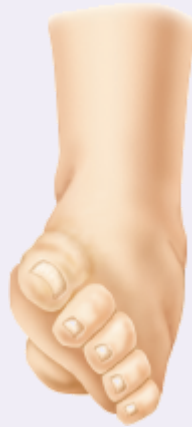

Inversion of the foot (*varus*)



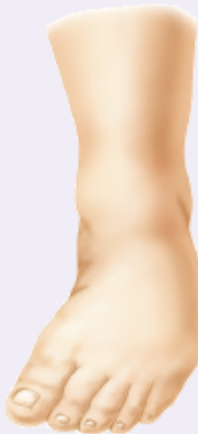

Metatarsus adductus in a child. The forefoot is adducted and not inverted.



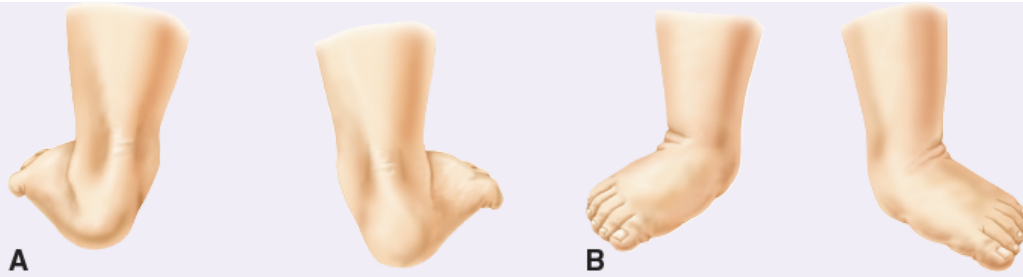

Pronation in a toddler. **A:** When viewed from behind, the hindfoot is everted. **B:** When viewed from the front, the forefoot is everted and abducted.

Table 25-15. Power of Prevention: Vaccine-Preventable Diseases

This table shows photographs of children with vaccine-preventable diseases. Childhood vaccines have been named the single most important clinical intervention in the world in terms of influence on public health. Because of vaccinations, we hope you will never see many of these conditions, but you should be able to identify them. Try to identify the diseases before reading the captions.



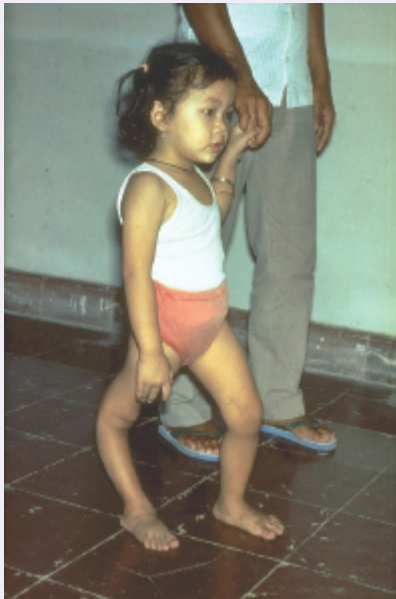

Polio

The deformed leg of this child is from polio



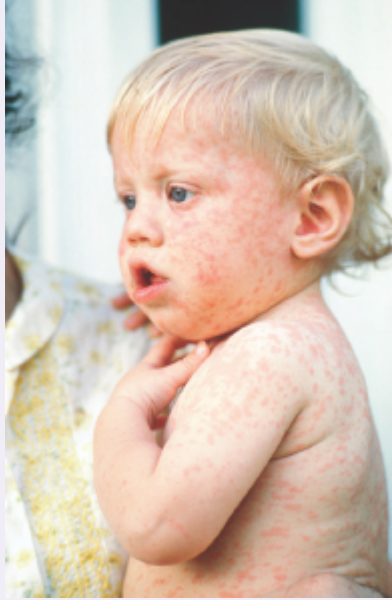

Measles

Characteristic rash of measles, in the presence of a child who also has coryza, conjunctivitis, fever, and this diffuse rash



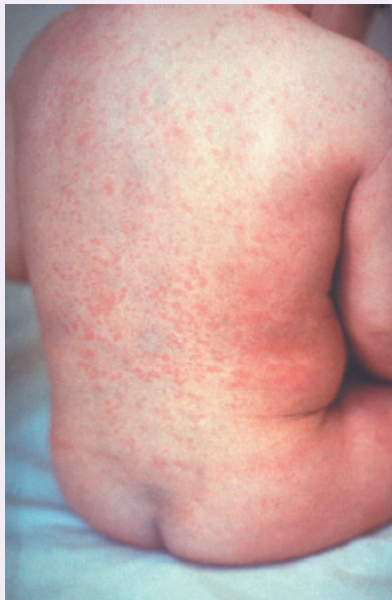

Rubella

Rubella rash on a child's back



Tetanus

Rigid newborn with neonatal tetanus



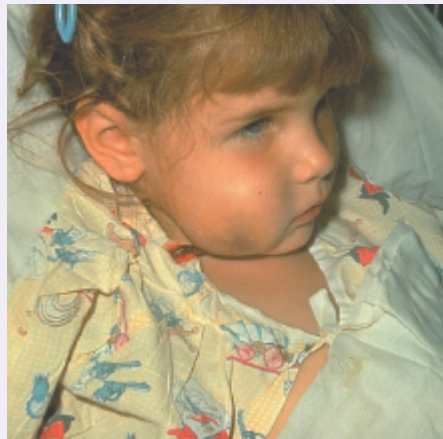

Haemophilus Influenzae

Type b

Buccal cellulitis from this invasive bacterial disease



Varicella

An infant with a severe form of varicella.



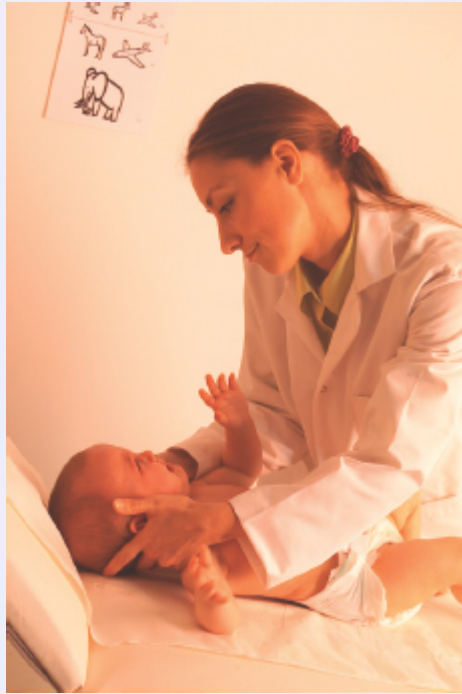

Meningitis

Nuchal rigidity



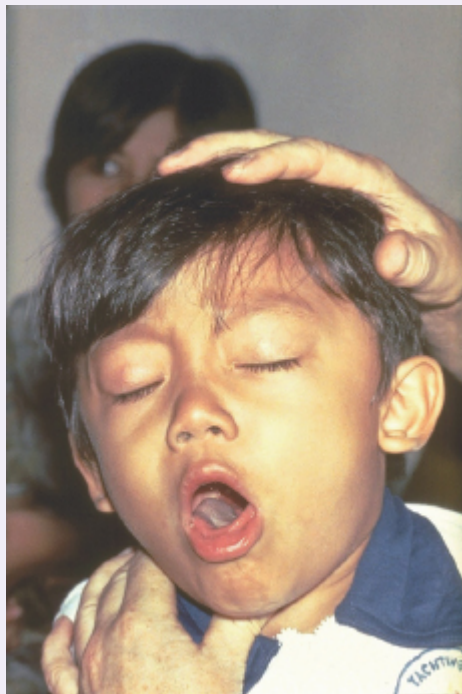

Pertussis

Paroxysmal cough with a “whoop” at the end



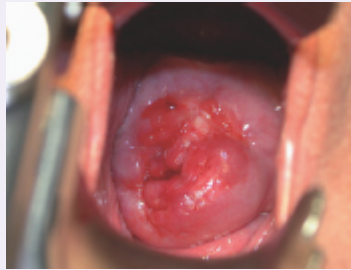

Cervical Cancer

Largely prevented through vaccination with human papillomavirus vaccine.



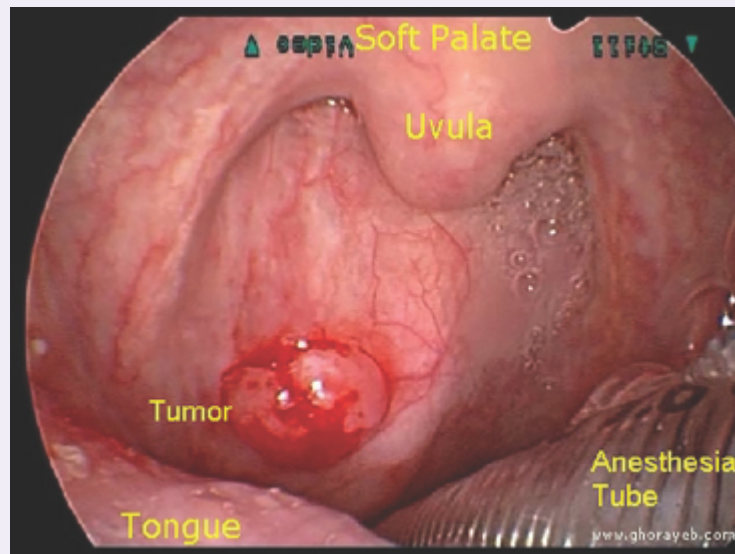

Sequelae of Human Papillomavirus: Oropharyngeal Cancer.

Sources of photos: *Polio*—Courtesy of World Health Organization; *Haemophilus influenzae*—Courtesy of Children’s Immunization Project, St. Paul, Minnesota; *Tetanus*—Courtesy of Centers for Disease Control and Prevention. *Pertussis*—Courtesy of Centers for Disease Control and Prevention; *Varicella*—Tagher G, Knapp L. *Pediatric Nursing*. Wolters Kluwer; 2020, Fig. 29-8; *Cervical Cancer*—Berek J. *Berek & Novak’s Gynecology*. 16th ed. Wolters Kluwer; 2020, Fig. 38-1; *Oropharyngeal Cancer*—From <http://www.ghorayeb.com/OropharyngealCarcinoma.html>. Reprinted with permission from Bechara Y. Ghorayeb, MD.

REFERENCES

1. Carey WB. *Developmental-behavioral Pediatrics*. 4th ed. Philadelphia, PA: Saunders/Elsevier; 2009.
2. Levine MD, Carey WB, Crocker AC. *Developmental-behavioral Pediatrics*. 3rd ed. Philadelphia, PA: Saunders; 1999.
3. Voigt RG, Macias MM, Myers SM, et al; American Academy of Pediatrics. Section on developmental and behavioral pediatrics. *Developmental and Behavioral Pediatrics*. 2nd ed. Itasca, IL: American Academy of Pediatrics; 2018.
4. Dixon SD, Stein MT. *Encounters with Children: Pediatric Behavior and Development*. 4th ed. Philadelphia, PA: Mosby Elsevier; 2006.
5. Squires J, Nickel RE, Eisert D. Early detection of developmental problems: strategies for monitoring young children in the practice setting. *J Dev Behav Pediatr*. 1996;17(6):420–427.
6. Gilbride KE. Developmental testing. *Pediatr Rev*. 1995;16(9):338–345.
7. Rydz D, Shevell MI, Majnemer A, et al. Developmental screening. *J Child Neurol*. 2005;20(1):4–21.
8. First LR, Palfrey JS. The infant or young child with developmental delay. *N Engl J Med*. 1994;330(7):478–483.
9. Wolraich M. *Disorders of Development and Learning*. 3rd ed. Hamilton, Ontario: BC Decker Inc.; 2003.
10. Council on Children With Disabilities, Section on Developmental Behavioral Pediatric, Bright Futures Steering Committee, Medical Home Initiatives for Children With Special Needs Project Advisory Committee. Identifying infants and young children with developmental disorders in the medical home: an algorithm for developmental surveillance and screening. *Pediatrics*. 2006;118(1):405–420.
11. Bricker DD, Squires J, Mounts L, et al. *Ages & Stages Questionnaires: A Parent-completed, Child-monitoring System*. 2nd ed. Baltimore, MD: Paul H. Brookes; 1999.
12. Coplan J, Gleason JR. Test-retest and interobserver reliability of the Early Language Milestone Scale, second edition. *J Pediatr Health Care*. 1993;7(5):212–219.
13. Robins DL, Fein D, Barton ML, et al. The modified checklist for autism in toddlers: an initial study investigating the early detection of autism and pervasive developmental disorders. *J Autism Dev Disord*. 2001;31(2):131–144.
14. Glascoe FP. *Collaborating with Parents: Using Parents' Evaluation of Developmental Status to Detect and Address Developmental and Behavioral Problems*. Nashville, TN: Ellsworth & Vandermeer; 1998.
15. Perrin EC, Sheldrick C, Visco Z, et al. The Survey of Well-being of Young Children (SWYC) user's manual. *SWYC User's Man*. 2016:1–157.
16. Sheldrick RC, Merchant S, Perrin EC. Identification of developmental-behavioral problems in primary care: a systematic review. *Pediatrics*. 2011;128(2):356–363.
17. Newacheck PW, Strickland B, Shonkoff JP, et al. An epidemiologic profile of children with special health care needs. *Pediatrics*. 1998;102(1 Pt 1):117–123.
18. Hagan JF, Shaw JS, Duncan PM. *Bright Futures: Guidelines for Health Supervision of Infants, Children, and Adolescents*. 4th ed. Elk Grove Village, IL: Bright Futures/American Academy of Pediatrics; 2017.

19. Pediatrics AAo. Bright Futures. <https://brightfutures.aap.org/Pages/default.aspx>. Accessed April 11, 2019.
20. Services USDoHaH. U.S. Preventive Services Task Force (USPSTF). Available at <http://www.ahrq.gov/professionals/clinicians-providers/guidelines-recommendations/guide>. Published 2014. Accessed April 11, 2019.
21. Pediatrics AAo. Immunization. Available at <http://www2.aap.org/immunization/izschedule.html>. Published February 2019. Accessed April 11, 2019.
22. Prevention CfDCa. Immunization schedules. Available at <https://www.cdc.gov/vaccines/schedules/hcp/imz/child-adolescent.html>. Published 2014. Accessed April 11, 2019.
23. Johnson CP, Blasco PA. Infant growth and development. *Pediatr Rev.* 1997;18(7):224–242.
24. Colson ER, Dworkin PH. Toddler development. *Pediatr Rev.* 1997;18(8):255–259.
25. Coplan J. Normal speech and language development: an overview. *Pediatr Rev.* 1995;16(3):91–100.
26. Brazelton TB. Working with families. Opportunities for early intervention. *Pediatr Clin North Am.* 1995;42(1):1–9.
27. Grummer-Strawn LM, Reinold C, Krebs NF; Centers for Disease Control and Prevention (CDC). Use of World Health Organization and CDC growth charts for children aged 0–59 months in the United States. *MMWR Recomm Rep.* 2010;59(RR-9):1–15.
28. Wright CM, Williams AF, Elliman D, et al. Using the new UK-WHO growth charts. *BMJ.* 2010;340:c1140.
29. Flynn JT, Kaelber DC, Baker-Smith CM, et al. Clinical practice guideline for screening and management of high blood pressure in children and adolescents. *Pediatrics.* 2017;140(3):e20171904.
30. Fleming S, Thompson M, Stevens R, et al. Normal ranges of heart rate and respiratory rate in children from birth to 18 years of age: a systematic review of observational studies. *Lancet.* 2011;377(9770):1011–1018.
31. Herzog LW, Coyne LJ. What is fever? Normal temperature in infants less than 3 months old. *Clin Pediatr (Phila).* 1993;32(3):142–146.
32. Fleming S, Gill P, Jones C, et al. The diagnostic value of capillary refill time for detecting serious illness in children: a systematic review and meta-analysis. *PLoS One.* 2015;10(9):e0138155.
33. Pindrik J, Ye X, Ji BG, et al. Anterior fontanelle closure and size in full-term children based on head computed tomography. *Clin Pediatr (Phila).* 2014;53(12):1149–1157.
34. Fong CT. Clinical diagnosis of genetic diseases. *Pediatr Ann.* 1993;22(5):277–281.
35. Hyvarinen L, Walther R, Jacob N, et al. Current understanding of what infants see. *Curr Ophthalmol Rep.* 2014;2(4):142–149.
36. Lees MH. Cyanosis of the newborn infant. Recognition and clinical evaluation. *J Pediatr.* 1970;77(3):484–498.
37. Callahan CW Jr, Alpert B. Simultaneous percussion auscultation technique for the determination of liver span. *Arch Pediatr Adolesc Med.* 1994;148(8):873–875.
38. Frank JE, Jacobe KM. Evaluation and management of heart murmurs in children. *Am Fam Physician.* 2011;84(7):793–800.

39. Reiff MI, Osborn LM. Clinical estimation of liver size in newborn infants. *Pediatrics*. 1983;71(1):46–48.
40. Burger BJ, Burger JD, Bos CF, et al. Neonatal screening and staggered early treatment for congenital dislocation or dysplasia of the hip. *Lancet*. 1990;336(8730):1549–1553.
41. Clinical practice guideline: early detection of developmental dysplasia of the hip. Committee on Quality Improvement, Subcommittee on Developmental Dysplasia of the Hip. American Academy of Pediatrics. *Pediatrics*. 2000;105(4 Pt 1):896–905.
42. American Academy of Pediatrics Task Force on Circumcision. Circumcision policy statement. *Pediatrics*. 2012;130(3):585–586.
43. Scherl SA. Common lower extremity problems in children. *Pediatr Rev*. 2004;25(2):52–62.
44. Zafeiriou DI. Primitive reflexes and postural reactions in the neurodevelopmental examination. *Pediatr Neurol*. 2004;31(1):1–8.
45. Luiz DM, Foxcroft CD, Stewart R. The construct validity of the Griffiths scales of mental development. *Child Care Health Dev*. 2001;27(1):73–83.
46. Aylward GP. Developmental screening and assessment: what are we thinking? *J Dev Behav Pediatr*. 2009;30(2):169–173.
47. Shamis DJ. Collecting the “facts”: vision assessment techniques: pearls and pitfalls. *American Orthoptic Journal*. 1996;46(1):7–13.
48. Blomgren K, Pitkaranta A. Current challenges in diagnosis of acute otitis media. *Int J Pediatr Otorhinolaryngol*. 2005;69(3):295–299.
49. Coker TR, Chan LS, Newberry SJ, et al. Diagnosis, microbial epidemiology, and antibiotic treatment of acute otitis media in children: a systematic review. *JAMA*. 2010;304(19):2161–2169.
50. Rothman R, Owens T, Simel DL. Does this child have acute otitis media? *JAMA*. 2003;290(12):1633–1640.
51. Pirozzo S, Papinczak T, Glasziou P. Whispered voice test for screening for hearing impairment in adults and children: systematic review. *BMJ*. 2003;327(7421):967.
52. American Academy of Pediatrics, Subcommittee on Management of Sinusitis and Committee on Quality Improvement. Clinical practice guideline: management of sinusitis. *Pediatrics*. 2001;108(3):798–808.
53. Wolf AMD, Wender RC, Etzioni RB, et al. American Cancer Society guideline for the early detection of prostate cancer: update 2010. *CA Cancer J Clin*. 2010;60:70–98.
54. Wald ER, Applegate KE, Bordley C, et al. Clinical practice guideline for the diagnosis and management of acute bacterial sinusitis in children aged 1 to 18 years. *Pediatrics*. 2013;132(1):e262–e280.
55. Tinanoff N, Reisine S. Update on early childhood caries since the Surgeon General’s Report. *Acad Pediatr*. 2009;9(6):396–403.
56. Assimakopoulos D, Patrikakos G, Fotika C, et al. Benign migratory glossitis or geographic tongue: an enigmatic oral lesion. *Am J Med*. 2002;113(9):751–755.
57. Ebell MH, Smith MA, Barry HC, et al. The rational clinical examination. Does this patient have strep throat? *JAMA*. 2000;284(22):2912–2918.

58. Akinbami LJ, Moorman JE, Liu X. Asthma prevalence, health care use, and mortality: United States, 2005–2009. *Natl Health Stat Report*. 2011(32):1–14.
59. Ashcraft KW. Consultation with the specialist: acute abdominal pain. *Pediatr Rev*. 2000;21(11):363–367.
60. Euser S, Alink LR, Stoltenborgh M, et al. A gloomy picture: a meta-analysis of randomized controlled trials reveals disappointing effectiveness of programs aiming at preventing child maltreatment. *BMC Public Health*. 2015;15:1068.
61. Bruce RW Jr. Torsional and angular deformities. *Pediatr Clin North Am*. 1996;43(4):867–881.
62. Ogden CL, Carroll MD, Kit BK, et al. Prevalence of obesity and trends in body mass index among US children and adolescents, 1999–2010. *JAMA*. 2012;307(5):483–490.
63. Ingelfinger JR. The child or adolescent with elevated blood pressure. *N Engl J Med*. 2014;371(11):1075.
64. Goldenring JM, Cohen E. Getting into adolescent heads. *Contemporary Pediatrics*. 1988;5(7):75–90.
65. Goldenring JM, Rosen DS. Getting into adolescent heads: An essential update. *Contemporary Pediatrics*. 2004;21:64–92.
66. Smith GL, McGuinness TM. Adolescent Psychosocial Assessment: The HEEADSSS. *J Psychosoc Nurs Ment Health Serv*. 2017;55(5):24–27.
67. Kann L, McManus T, Harris WA, et al. Youth risk behavior surveillance—United States, 2017. *MMWR Surveill Summ*. 2018;67(8):1–114.
68. Rider GN, McMorris BJ, Gower AL, et al. Health and care utilization of transgender and gender nonconforming youth: a population-based study. *Pediatrics*. 2018;141(3):e20171683.
69. Hoffman ND, Freeman K, Swann S. Healthcare preferences of lesbian, gay, bisexual, transgender and questioning youth. *J Adolesc Health*. 2009;45(3):222–229.
70. Meckler GD, Elliott MN, Kanouse DE, et al. Nondisclosure of sexual orientation to a physician among a sample of gay, lesbian, and bisexual youth. *Arch Pediatr Adolesc Med*. 2006;160(12):1248–1254.
71. Arreola S, Neilands T, Pollack L, et al. Childhood sexual experiences and adult health sequelae among gay and bisexual men: defining childhood sexual abuse. *J Sex Res*. 2008;45(3):246–252.
72. Spigarelli MG. Adolescent sexual orientation. *Adolesc Med State Art Rev*. 2007;18(3):508–518, vii.
73. Committee on Practice and Ambulatory Medicine. Use of chaperones during the physical examination of the pediatric patient. *Pediatrics*. 2011;127(5):991–993.
74. Biro FM, Galvez MP, Greenspan LC, et al. Pubertal assessment method and baseline characteristics in a mixed longitudinal study of girls. *Pediatrics*. 2010;126(3):e583–e590.
75. Herman-Giddens ME, Slora EJ, Wasserman RC, et al. Secondary sexual characteristics and menses in young girls seen in office practice: a study from the Pediatric Research in Office Settings network. *Pediatrics*. 1997;99(4):505–512.
76. Biro FM, Greenspan LC, Galvez MP, et al. Onset of breast development in a longitudinal cohort. *Pediatrics*. 2013;132(6):1019–1027.
77. Oeffinger KC, Fontham ET, Etzioni R, et al. Breast cancer screening for women at average risk: 2015 guideline update from the American Cancer Society. *JAMA*. 2015;314(15):1599–1614.

78. ACOG Committee on Adolescent Health Care. ACOG committee opinion no. 350, November 2006: breast concerns in the adolescent. *Obstet Gynecol.* 2006;108(5):1329–1336.
79. Herman-Giddens ME, Steffes J, Harris D, et al. Secondary sexual characteristics in boys: data from the pediatric research in office settings network. *Pediatrics.* 2012;130(5):e1058–e1068.
80. McCrory P, Meeuwisse WH, Aubry M, et al. Consensus statement on concussion in sport—the 4th International Conference on Concussion in Sport held in Zurich, November 2012. *PM R.* 2013;5(4):255–279.
81. Metzl JD. Preparticipation examination of the adolescent athlete: part 1. *Pediatr Rev.* 2001;22(6):199–204.
82. Metzl JD. Preparticipation examination of the adolescent athlete: part 2. *Pediatr Rev.* 2001;22(7):227–239.

CHAPTER 26

Pregnant Woman

The Bates' suite offers these additional resources to enhance learning and facilitate understanding of this chapter:

- *Bates' Pocket Guide to Physical Examination and History Taking*, 9th edition
- thePoint online resources, for students and instructors:
<http://thepoint.lww.com>

ANATOMY AND PHYSIOLOGY

Physiologic Hormonal Changes

Multiple physiologic changes occur in the setting of normal pregnancy, many mediated by endocrinologic changes. These complex, albeit normal, hormonal variations of pregnancy result in visible changes in anatomy (Fig. 26-1). The basal metabolic rate increases 15% to 20% during pregnancy, increasing daily energy demands by an estimated 85, 285, and 475 kcal/d in the first, second, and third trimesters, respectively.¹



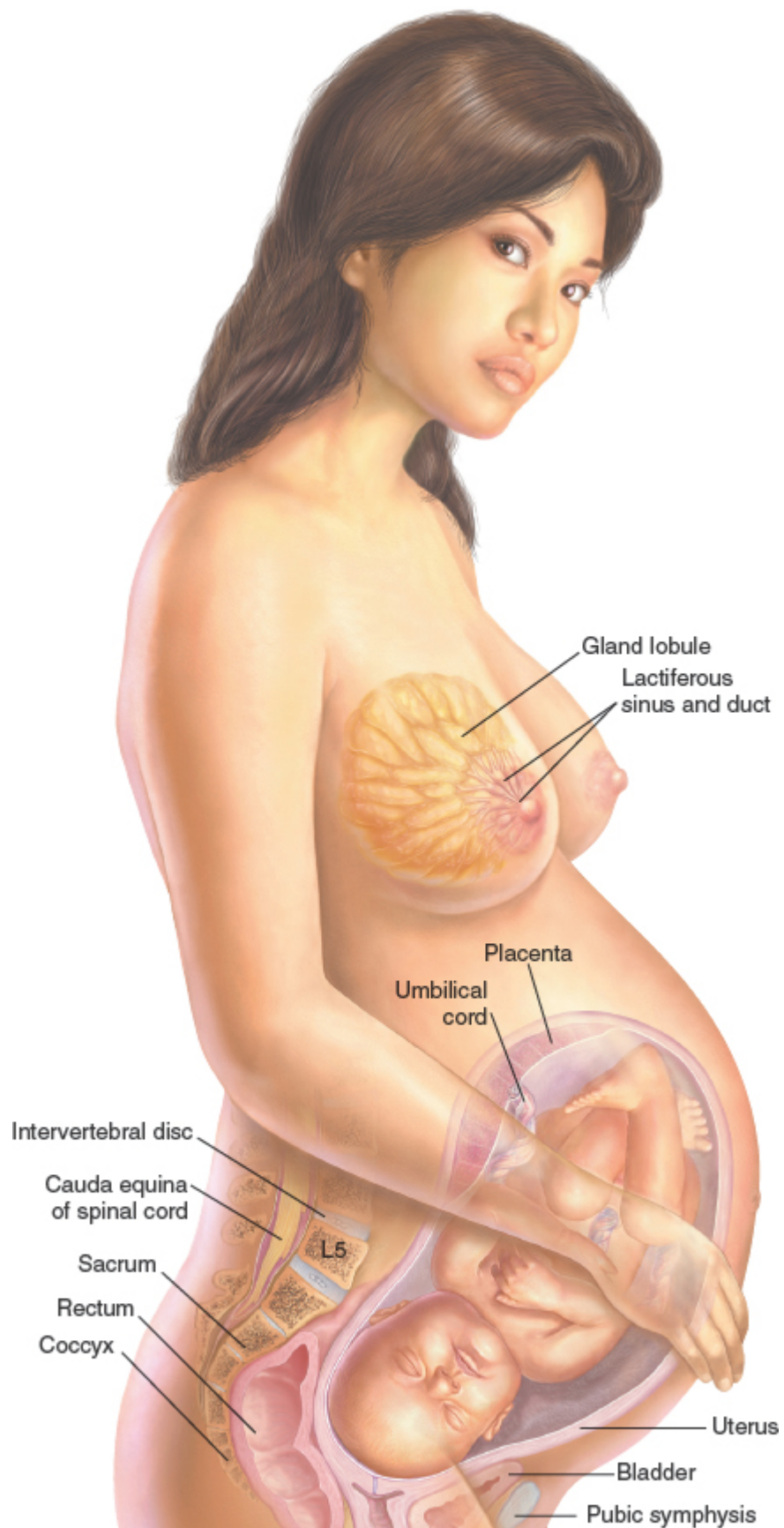

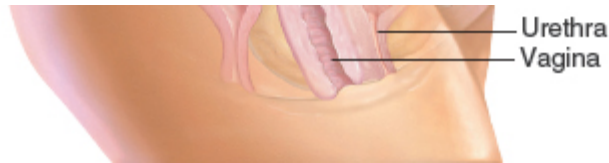

FIGURE 26-1. Pregnant woman with breast and uterine changes. Anatomic relation of uterus with near-term infant to nearby structures also shown.

- *Estrogen* promotes endometrial growth that supports the early embryo. It appears to stimulate marked enlargement of the pituitary gland (by up to 135%) and increased prolactin output from its anterior lobe, which readies breast tissue for lactation.¹ Estrogen also contributes to the hypercoagulable state that puts pregnant women at four to five times higher risk for thromboembolic events, primarily in the venous system.²
- *Progesterone* levels increase throughout pregnancy, leading to increased tidal volume and alveolar minute ventilation, though respiratory rate remains constant; respiratory alkalosis and subjective shortness of breath result from these changes.³ Decreased gastrointestinal motility from progesterone contributes to gastroesophageal reflux, constipation, and biliary diseases in pregnancy (such as cholelithiasis and cholestasis). Progesterone relaxes tone in the ureters and bladder, causing hydronephrosis (in the right ureter more than the left) and an increased risk of bacteriuria.¹
- *Human chorionic gonadotropin (hCG)* has five variant subtypes. Two are crucial to maintaining the pregnancy, one produced by the corpus luteum in early pregnancy to stabilize the endometrium and prevent loss of the early embryo. The other is produced by the placenta throughout gestation, supporting progesterone synthesis. Serum and urine pregnancy assays test primarily for the two pregnancy-related hCG variants; the other three isoforms are produced by different cancers and the pituitary gland.⁴
- *Placental growth hormone* influences fetal growth and the development of preeclampsia.¹ *Human placental lactogen* (related to the placental growth hormone family) and other hormones contribute to insulin resistance during pregnancy and the development of gestational diabetes (GDM), which carries a lifetime risk of progressing to type 2 diabetes of up to 60%.^{5–7}

- *Thyroid function* changes include an increase in *thyroid-binding globulin* due to rising levels of estrogen and cross-stimulation of *thyroid-stimulating hormone (TSH)* receptors by beta-hCG. This results in a slight increase, usually in the normal range, in serum concentrations of free T3 and T4, while serum TSH concentrations appropriately decrease. This transient apparent “hyperthyroidism” should be considered physiologic.⁸ Normal pregnancy is considered a euthyroid state throughout all trimesters.
- *Relaxin* is secreted by the corpus luteum and placenta and is involved in the remodeling of reproductive tract connective tissue to facilitate delivery, increased renal hemodynamics, and increased serum osmolality. Despite its name, relaxin does not affect peripheral joint laxity during pregnancy.
- *Erythropoietin* increases during pregnancy, which raises erythrocyte mass. Plasma volume increases to a greater extent, causing relative hemodilution and physiologic anemia, which can protect against blood loss during birth.

Anatomic Changes

Changes in the breasts, abdomen, and urogenital tract are the most visible signs of pregnancy. Multiple organ systems are affected in pregnancy with important changes to the physiology of the nonpregnant state (see [Table 26-1](#), Physiologic Changes in Normal Pregnancy, pp. 1117–1119). Also, review the anatomy and physiology of these body systems in [Chapter 18](#), Breasts and Axillae; [Chapter 19](#), Abdomen; and [Chapter 21](#), Female Genitalia.

External Abdomen.

As the skin over the abdomen stretches to accommodate the fetus, purplish striae gravidarum or “stretch marks” and a **linea nigra**, a brownish black pigmented vertical stripe along the midline skin, may appear ([Fig. 26-2](#)). As tension on the abdominal wall increases with advancing pregnancy, the rectus abdominis muscles may separate at the midline, called *diastasis recti*. If diastasis is severe, especially in multiparous women, only a layer of skin, fascia, and peritoneum may cover the anterior uterine wall, and fetal parts may be palpable through this muscular gap.

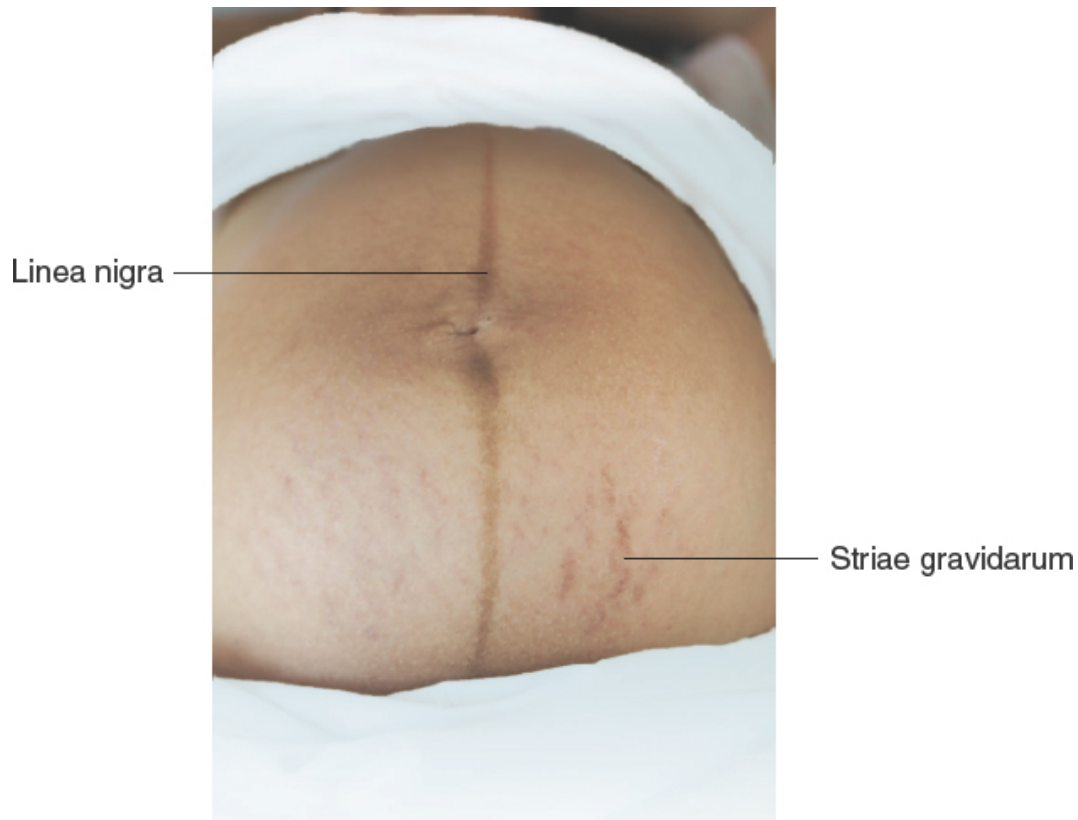

FIGURE 26-2. Striae gravidarum or “stretch marks” and linea nigra in the abdomen.

Uterus.

Muscle cell hypertrophy, increases in fibrous and elastic tissue, and development of blood vessels and lymphatics all contribute to growth of the uterus. The uterus increases in weight from approximately 70 g at conception to almost 1,100 g at delivery, when it accommodates from 5 to 20 L of fluid.¹ In the first trimester, the uterus is confined to the pelvis and shaped like an inverted pear; it may retain its prior *anteverted* (forward-leaning), *retroverted* (backward-leaning), or *retroflexed* (backward-bent) position. By the second trimester (12 to 14 weeks), the gravid uterus becomes externally palpable as it expands into a globular shape beyond the pelvic brim. Also, during this time, the enlarging fetus pushes the uterus into an anteverted position that encroaches into the space usually occupied by the bladder, triggering frequent voiding. The intestines are displaced laterally and superiorly. There is also a slight uterine dextrorotation to accommodate the rectosigmoid structures on the left side of the pelvis.

The uterus stretches its own supporting ligaments, causing “*round ligament pain*” in the lower quadrants.

This dextrorotation leads to greater discomfort on the right side as well as increased right-sided hydronephrosis.¹

Growth patterns of the gravid uterus are shown in [Figure 26-3](#), demonstrating the correlation between gestational age and measurable fundal height. Sagittal depictions of the gravid abdomen during each trimester appear in [Figures 26-4 to 26-6](#).

Vagina.

Increased vascularity throughout the pelvis gives the vagina and cervix a bluish color, known as the **Chadwick sign**. The vaginal walls appear deeply rugated due to thicker mucosa, loosening of connective tissue, and hypertrophy of smooth muscle cells. Normal vaginal secretions may become thick, white, and more profuse, known as **leukorrhea of pregnancy**. Increased glycogen stores in the vaginal epithelium give rise to a proliferation of *Lactobacillus acidophilus*, which lowers the vaginal pH. This acidification protects against some vaginal infections, but at the same time, increased glycogen may contribute to higher rates of vaginal candidiasis.

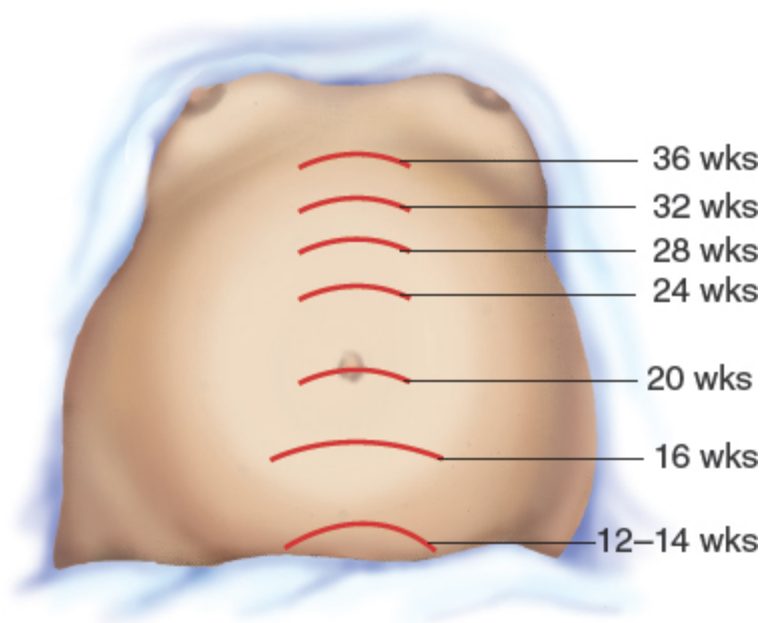

FIGURE 26-3. Uterine fundal height by weeks of pregnancy.

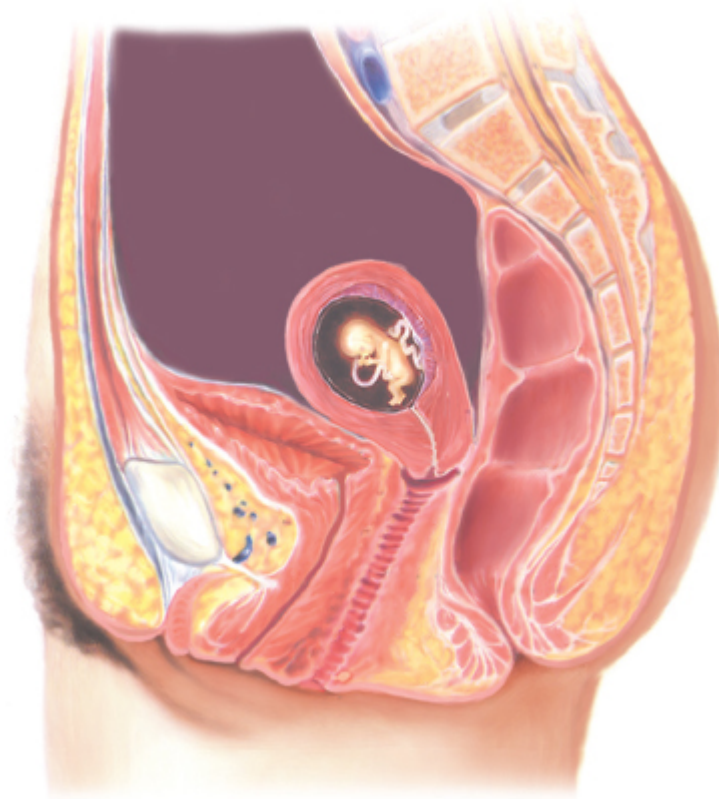

FIGURE 26-4. Sagittal depiction of the gravid abdomen during first trimester (1–12 weeks).

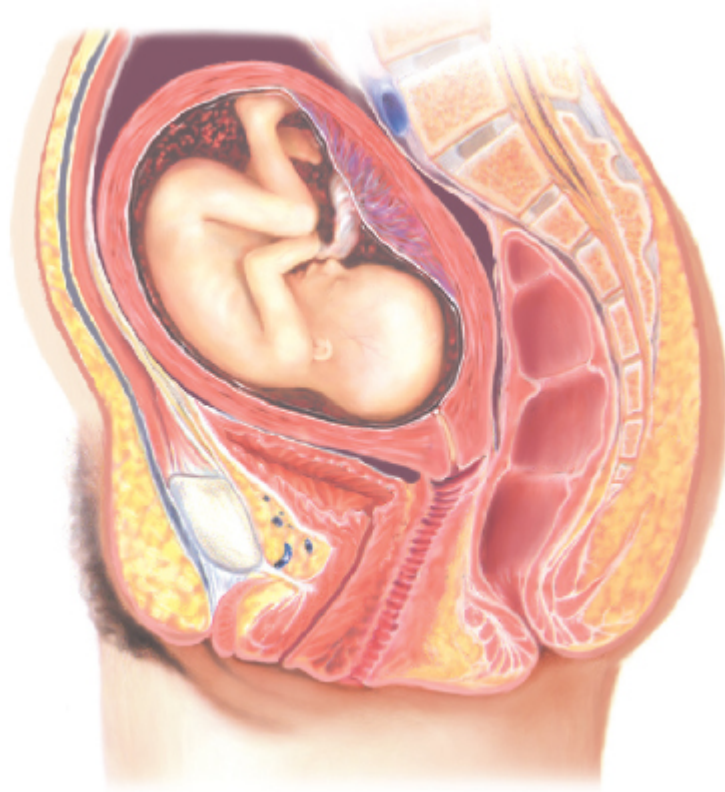

FIGURE 26-5. Sagittal depiction of the gravid abdomen during second trimester (13–26 weeks).

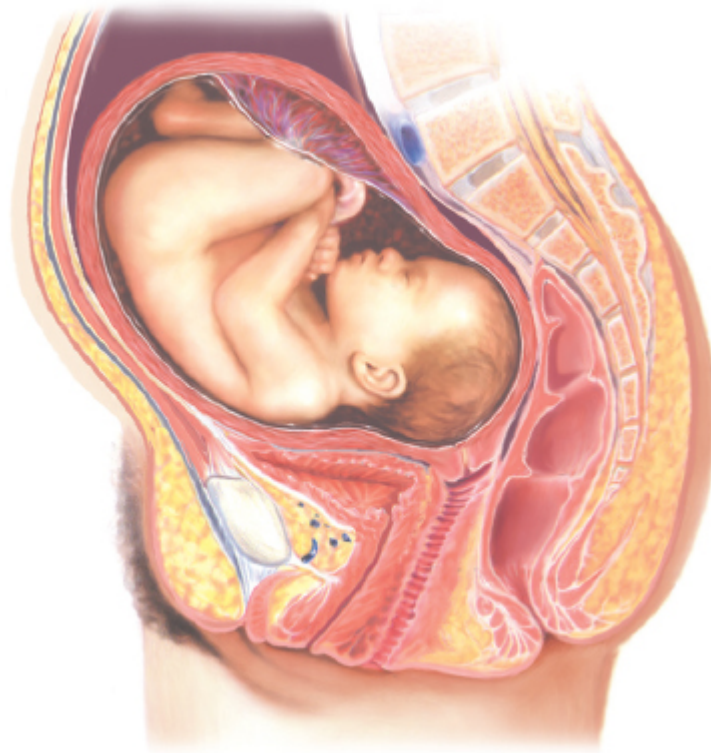

FIGURE 26-6. Sagittal depiction of the gravid abdomen during third trimester (27–40 weeks).

Cervix.

Approximately 1 month after conception, the cervix softens and also becomes bluish or cyanotic in color, reflecting the increased vascularity, edema, and glandular hyperplasia throughout the cervix.¹ *Hegar sign* is the palpable softening of the cervical isthmus, the portion of the uterus that narrows into the cervix, illustrated in [Figure 26-7](#). This cervical remodeling involves rearrangement of the cervical connective tissue that decreases collagen concentration and facilitates **cervical dilation** during delivery. Copious cervical secretions fill the cervical canal soon after conception with a tenacious mucus plug that protects the uterine environment from outside pathogens and is expelled as bloody show at delivery.

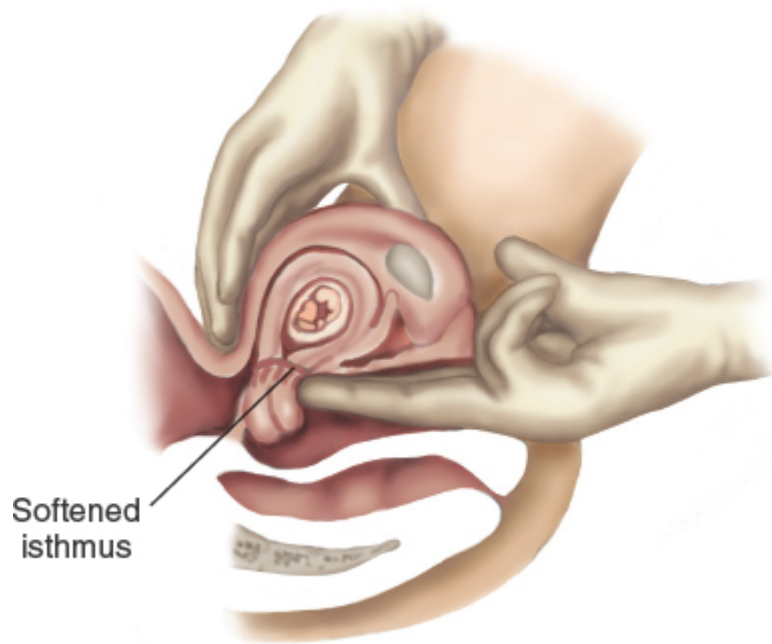

FIGURE 26-7. Hegar sign, palpable softening of the cervical isthmus.

Adnexae.

Early in pregnancy, the corpus luteum, which is the ovarian follicle that has discharged its ovum, may be prominent enough to be felt on the affected ovary as a small nodule; this disappears by mid-pregnancy as the placenta takes over hormonal support of the developing pregnancy.

Breasts.

The breasts become moderately enlarged due to hormonal stimulation that causes increased vascularity and glandular hyperplasia (Fig. 26-8). By the end of the first trimester, the breasts become more nodular. The nipples become larger and more erectile, with darker areolae and more pronounced Montgomery glands. The venous pattern over the breasts becomes visibly more prominent as pregnancy progresses. In the second and third trimesters, some women secrete *colostrum*, a thick, yellowish, nutrient-rich precursor to milk. **Breast tenderness may make them more sensitive during examination.**

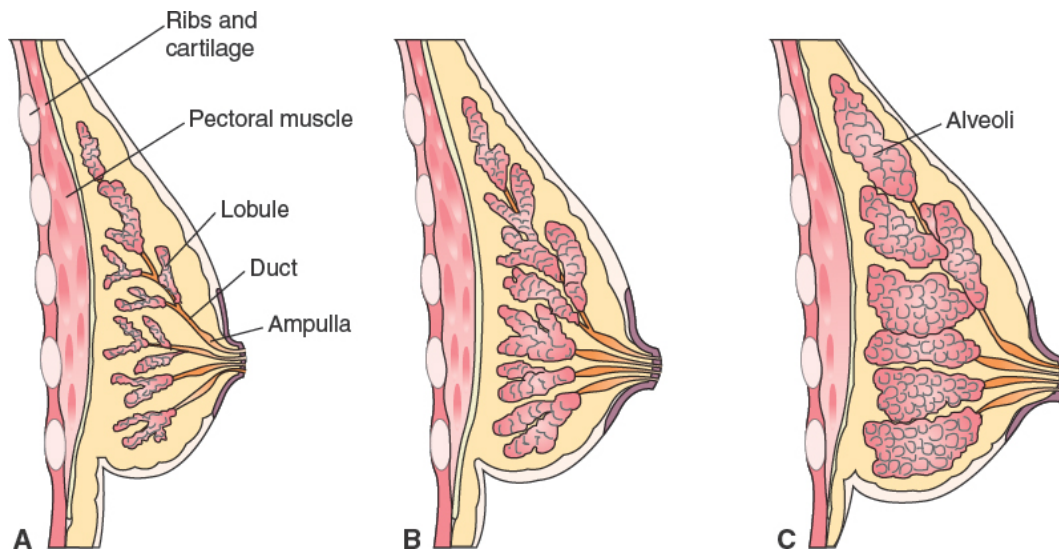

FIGURE 26-8. Comparison of the nonpregnant, nonlactating, adult breast (A); pregnant breast (B); and lactating breast (C). In C, note the increased size of the overall breast, as well as its ducts and lobules. (From Evans RJ et al. *Canadian Maternity, Newborn & Women's Health Nursing*. 2nd ed. Wolters Kluwer; 2015, [Fig. 21-3](#).)

HEALTH HISTORY: GENERAL APPROACH

Prenatal visits are an opportunity to engage the pregnant adult in routine medical care and optimize obstetric outcomes for both mother and fetus. In general, the prenatal visit should review symptoms of concern for the pregnant patient, assess maternal and fetal well-being, and provide anticipatory guidance for the upcoming gestational weeks before the next visit. While many pregnant patients will present for care with a family member or partner present, the examiner should also remember to interview the patient privately, as some components of the history and health screening may be unknown to the other people in the room who are present to support the patient. This is particularly true with respect to past obstetric history, attitudes toward the pregnancy, substance use, sexually transmitted infections, and intimate partner violence. During the initial visit, take the health history while she is still clothed.

Components of the Initial Prenatal Visit

- Confirmation of pregnancy

- Determining gestational age and expected date of delivery
- Symptoms of pregnancy
- Concerns and attitudes toward the pregnancy
- Current health and past clinical history
- Past obstetric history
- Risk factors for maternal and fetal health
- Family history of patient and father of the newborn
- Plans for genetic screening and aneuploidy testing
- Plans for breastfeeding
- Plans for postpartum contraception

Initial Prenatal History

Prenatal care focuses on optimizing health and minimizing risk for the mother and fetus.

The goals of the initial prenatal visit are to define the health status of the mother and fetus, confirm the pregnancy and estimate gestational age, develop a plan for continuing care, and counsel the mother about her expectations and concerns. Initial prenatal visits are best timed early in pregnancy but may occur at later in gestation; tailor your history to where it falls during the mother's gestational cycle. During subsequent visits, you should assess any interval changes in the health status of both the mother and fetus, review specific physical examination findings related to the pregnancy, and provide counseling and timely preventive screenings.

Confirmation of Pregnancy.

Ask about confirmation of pregnancy: Has the patient had a confirmatory urine pregnancy test, and when? When was her last menstrual period (LMP)? Has she had an ultrasound to establish dates? Explain that serum pregnancy tests are rarely required to confirm pregnancy.

Determining Gestational Age and Expected Date of Delivery.

Accurate dating is best done early and contributes to appropriate management of the pregnancy (Box 26-1). Dating establishes the timeframe for reassuring the patient about normal progress, establishing paternity,

timing screening tests, tracking fetal growth, and effectively triaging preterm and postdated labor.

Symptoms of Pregnancy.

Has the patient had missed periods, breast tenderness, nausea or vomiting, fatigue, or urinary frequency? See [Box 26-2](#) for a list of normal as well as concerning symptoms.

Concerns and Attitudes Toward Pregnancy.

Ask how the patient feels about the pregnancy. Is she excited, concerned, or scared? Was the pregnancy planned and desired? If not, does she plan to complete the pregnancy to term, terminate, or consider adoption? Is a partner, father of the baby, or other family support network involved? As you elicit her viewpoints, use open-ended questions and be flexible and nonjudgmental. Respect diverse family structures, such as extended family support, single parenthood, or pregnancy conceived by sperm donation with or without a partner of either gender. Support the patient's choices when unexpected admissions arise, such as a pregnancy resulting from a coerced sexual act, or the wish to end the pregnancy.

Box 26-1. Determining Gestational Age and the Expected Date of Delivery

- **Gestational age.** To establish gestational age, count the number of weeks and days from the first day of the LMP. If the actual date of conception is known (as with in vitro fertilization), a conception age which is 2 weeks less than the menstrual age can be used to calculate *menstrual age* (i.e., a corrected or adjusted LMP dating) to establish dating. *Counting this menstrual age from the LMP, although biologically distinct from date of conception, is the standard means of calculating fetal age, yielding an average pregnancy length of 40 weeks.*
- **Expected date of delivery (EDD).** The EDD is 40 weeks from the first date of the LMP. Using the *Naegle rule*, the EDD can be estimated by taking the LMP, adding 7 days, subtracting 3 months, and adding 1 year. For example:
 - LMP = November 26, 2020
 - +7 days = December 2, 2020
 - -3 months = September 2, 2020
 - +1 year = September 2, 2021 = EDD
- **Tools for calculations.** Pregnancy wheels and online calculators are commonly used to calculate the EDD. However, pregnancy wheels vary widely in quality and accuracy. Online calculators may be more reliable but should be checked for accuracy before routine use.

- **Limitations on pregnancy dating.** Patient recall of the LMP is highly variable. Even when this date is accurate, the LMP can be affected by hormonal contraceptives, menstrual irregularities, or variations in ovulation that result in atypical cycle lengths. LMP dating should be checked against physical examination markers such as fundal height, and any wide discrepancies should be clarified by ultrasound evaluation. In clinical practice, dating by ultrasound is widespread, regardless of the certainty of the LMP, even though this approach is not currently endorsed by national guidelines.

Box 26-2. Common Concerns during Pregnancy and Their Explanations

Common Concerns	Trimester	Explanation
Abdominal pain (lower)	Second	Rapid growth in the second trimester causes tension and stretching of the round ligaments that support the uterus, causing sharp or cramping pain with movement or position change
Abdominal striae	Second or third	Stretching of the skin and tearing of the collagen in the dermis contribute to thin, usually pink, bands, or <i>striae gravidarum</i> (stretch marks). These may persist or fade over time after delivery.
Amenorrhea (missed periods)	All	High levels of estrogen, progesterone, and hCG build up the endometrium and prevent menses, causing a missed period, which is often the first noticeable sign of pregnancy.
Backache	All	Hormonally induced relaxation of the pelvic ligaments contributes to musculoskeletal aches. Lordosis required to balance the gravid uterus contributes to lower back strain. Breast enlargement may contribute to upper backaches.
Breast tenderness/tingling	First	Pregnancy hormones stimulate the growth of breast tissue, which causes swelling and possible aching, tenderness, and tingling. Increased blood flow can make delicate veins more visible beneath the skin.
Constipation	All	Constipation results from slowed gastrointestinal transit due to hormonal changes, dehydration from nausea and vomiting, and the supplemental iron in prenatal vitamins.
Contractions	Third	Irregular and unpredictable uterine contractions (<i>Braxton Hicks</i> contractions) are rarely associated with labor. Contractions that become regular or painful should be evaluated for onset of labor.
Edema	Third	Decreased venous return, obstruction of lymphatic flow, and reduced plasma colloid oncotic pressure commonly

		cause lower extremity edema. However, sudden severe edema and hypertension may signal preeclampsia.
Fatigue	First/Third	Fatigue is related to the rapid change in energy requirements, sedative effects of progesterone, changes in body mechanics due to the gravid uterus, and sleep disturbance. Many women report increased energy and well-being during the second trimester.
Heartburn	All	Progesterone relaxes the lower esophageal sphincter, allowing gastric contents to reflux into the esophagus. The gravid uterus also exerts physical pressure against the stomach with increasing gestational age, contributing to reflux symptoms. ¹
Hemorrhoids	All	Hemorrhoids may be caused by constipation, decreased venous return from increasing pressure in the pelvis, compression by fetal parts, and changes in activity level during pregnancy.
Loss of mucus plug	Third	Passage of the mucus plug is common during labor but may occur prior to the onset of contractions. As long as there are no regular contractions, bleeding, or loss of fluid, loss of the mucus plug is unlikely to trigger the onset of labor.
Nausea and/or vomiting	First	This is poorly understood but appears to reflect hormonal changes, slowed gastrointestinal peristalsis, alterations in smell and taste, and sociocultural factors. Up to 75% of women experience nausea in pregnancy. ⁹ Hyperemesis gravidarum is vomiting with weight loss of >5% of prepregnancy weight.
Urinary frequency	All	Increases in blood volume and filtration rate through the kidneys result in increased urine production, while pressure from the gravid uterus reduces potential space for the bladder. Dysuria or suprapubic pain should be investigated for urinary tract infection.
Vaginal discharge	All	Asymptomatic milky white discharge, leukorrhea, results from increased secretions from vaginal and cervical epithelium due to vasocongestion and hormonal changes. Any foul-smelling or pruritic discharge should be investigated.

Current Health and Past Clinical History.

Explore any past or present clinical conditions. Pay particular attention to conditions that affect pregnancy, such as abdominal surgeries, hypertension, diabetes, cardiac disorders including childhood surgery for congenital heart disease, asthma, autoimmune disorders, hypercoagulability states from lupus

anticoagulant or anticardiolipin antibodies, mental health disorders such as postpartum depression, human immunodeficiency virus (HIV), sexually transmitted infections (STIs), and abnormal Pap smears.

Past Obstetric History.

How many prior pregnancies has the patient had? How many were term deliveries, preterm deliveries, spontaneous and terminated pregnancies, and how many were live births? Were preterm births spontaneous or iatrogenic? Were there any complications from diabetes, hypertension, preeclampsia, intrauterine growth restriction, or preterm labor in any of the prior pregnancies? Were deliveries by vaginal delivery, assisted delivery (vacuum or forceps), or cesarean section? Were there any complications during labor and delivery such as large babies (fetal macrosomia), fetal distress, or emergency interventions? Were prior deliveries complicated by shoulder dystocia or postpartum hemorrhage?

A nomenclature for pregnancy outcomes has been developed and has evolved over time. It is often part of any oral or written communication related to a woman's reproductive history. *Gravidity* refers to the number of times that a woman has been pregnant, and *parity* is the number of times that she has given birth to a fetus to a viable age (≥ 24 gestational weeks), regardless of whether the child was born alive or was stillborn. For example, a woman who is described as “gravida 2, para 2” (G2P2) has had two pregnancies and two deliveries after 24 weeks, and a woman who is described as “gravida 2, para 0” (G2P0) has had two pregnancies, neither of which survived to a gestational age of 24 weeks.¹⁰

Parity is further broken down into *term deliveries*, *preterm deliveries*, *abortions* (spontaneous abortions and terminated pregnancies), and *living children*, which yields the mnemonic “TPAL” when listed in that order. A woman with two spontaneous losses prior to 20 weeks' gestation, three living children who were delivered at term, and a current pregnancy, would be referred to as “G6P3023.” One common error is to assign a multiple pregnancy, for example, twins, as a count of two for either gravity or parity. In practice, each pregnancy receives only one count in any of the categories regardless of the number of fetuses, except for *living children*, when all are counted. So, for a first pregnancy with twins delivered at term, the correct designation is G1P1002.

Risk Factors for Maternal and Fetal Health.

Does she use tobacco, alcohol, or illicit drugs? What about prescription medications, over-the-counter drugs, or herbal preparations? Does she have any toxic exposures at work, at home, or in other settings? Is her nutritional intake adequate, or is she at risk from obesity? Does she have an adequate social support network and source of income? Are there unusual sources of stress at home or work? Is there any history of physical abuse or intimate partner violence?

Family History.

Ask about the genetic and family history of the patient and her partner and/or father. What are the ethnic backgrounds of the patient and father? Is there any family history of genetic diseases such as sickle cell anemia, cystic fibrosis, or muscular dystrophy, among others? Have babies in the family had any congenital problems?

Plans for Genetic Testing and Aneuploidy Screening.

All pregnant patients should be offered both aneuploidy screening and diagnostic genetic testing to rule out common chromosomal aneuploidies, such as trisomies 21, 18, and 13 and sex-chromosome abnormalities.^{11,12} Additionally, carrier screening for certain autosomal-recessive disorders such as Tay–Sachs disease, spinal muscular atrophy (SMA), cystic fibrosis (CF), and fragile X syndrome is recommended for targeted screening along with hemoglobin electrophoresis to test for hemoglobinopathies.^{12,13} Some centers offer extended carrier screening, which should be discussed and offered to the patient, if available.

Plans for Breastfeeding.

Breastfeeding protects the baby against a variety of infectious and noninfectious conditions and exerts a protective effect on the mother against breast cancer and other conditions.^{14–16} Education during pregnancy and clinician encouragement increase the subsequent rate and duration of maternal breastfeeding.

Plans for Postpartum Contraception.

Initiate this discussion early, as postpartum contraception reduces the risk of unintended pregnancy and shortened interpregnancy intervals, which are linked to increases in adverse pregnancy outcomes.^{17,18} Plans for

contraception will depend on the patient's preferences, clinical history, and decision about breastfeeding.

Concluding the Initial Visit.

As you conclude the visit, reaffirm your commitment to the woman's health and her concerns during pregnancy. Review your findings, discuss any tests or screenings that are needed, and ask if she has further questions. Reinforce the need for regular prenatal care and review the timing of future visits. Record your findings in the prenatal record.

Subsequent Prenatal Visits

Though the optimal number of prenatal appointments has not been well established, obstetric visits traditionally follow a set schedule: monthly until 28 gestational weeks, then biweekly until 36 weeks, then weekly until delivery.¹⁹ Update and document the history at every visit, especially fetal movement felt by the patient, contractions, leakage of fluid, and vaginal bleeding. The physical examination findings at every visit should include vital signs (especially blood pressure and weight), fundal height, verification of fetal heart rate (FHR), and determination of fetal position and activity, as described in Techniques of Examination to follow. At each visit, the urine should be tested for infection, glucose, and protein.

PHYSICAL EXAMINATION: GENERAL APPROACH

As with history taking, the physical examination in the pregnant woman is primarily focused and problem based. The exception is the first prenatal visit, when a complete physical examination is required and includes a breast and pelvic examination of the gravid patient. Patients may resist any part of this examination. This reluctance may stem from personal circumstances (e.g., sexual assault) or cultural boundaries which should be explored and understood.

Due to both the physiologic changes of pregnancy and the sensitive nature of the examination, priority must be given to the patient's comfort and privacy,

considering her individual and cultural sensitivities. If partners or children are present, ask if she wants them to stay during the physical examination. If she has never had a pelvic examination, take the time to explain what is involved and seek her cooperation with each step. Concerns about modesty should be balanced against the need for a complete examination.

To ease examination of the breasts and abdomen, ask the patient to wear a gown with the opening in front. Make sure that the equipment and examining tables accommodate pregnant patients who are obese. Also, this may be the opportune time to ask the patient to empty her bladder prior to starting especially prior to the pelvic examination.

TECHNIQUES OF EXAMINATION

Key Components of the Examination of the Pregnant Woman

- Assess general health, emotional state, nutritional status, and neuromuscular coordination.
- Measure height and weight. Calculate BMI.
- Measure the blood pressure at every visit.
- Inspect the head and neck (facial skin changes or edema, hair condition and distribution, conjunctival pallor, nasal congestion or epistaxis, teeth and gum health, thyroid masses or nodules).
- Inspect, percuss, and auscultate the thorax and lungs.
- Palpate location of the apical impulse.
- Auscultate the heart (S₁ splitting, murmurs, venous hum or mammary souffle).
- Inspect the abdomen (striae, scars, size, shape, and contour).
- Palpate the abdomen (masses, fetal movement, uterine contractility and fundal height).
- Auscultate fetal heart tones (location, rate and rhythm).
- Inspect the external genitalia (labial varicosities, cystoceles, rectoceles, lesions, sores, Bartholin and Skene gland tenderness and cysts).

- Inspect the internal genitalia by performing speculum and bimanual examinations.
 - *Speculum examination:* Inspect the cervix (color, shape, os closure) and vaginal walls (color, relaxation, rugae, and discharge). Perform a Pap smear if indicated.
 - *Bimanual examination:* Palpate the cervix (length, os), uterus (shape, consistency, and position), adnexa (masses, tenderness), pelvic floor strength.
- Inspect the anus (masses or hemorrhoids).
- Examine the extremities (varicosities, edema) and elicit reflexes (hyperreflexia).
- Perform Leopold maneuvers (if indicated).

Positioning

In early pregnancy, the patient can be examined in the supine position. In later trimesters, the patient should adopt the semi-sitting position with the knees bent ([Fig. 26-9](#)) or with a slight leftward decubitus position. This position is more comfortable and reduces the weight of the gravid uterus on the descending aorta and inferior vena cava. The pregnant woman should avoid lying supine for long periods. Most portions of the examination (except the pelvic examination) should be done in the sitting or left-side-lying position. During the examination, encourage the patient to sit upright if she feels lightheaded; make sure she takes her time if she needs to stand up. Complete your examination relatively quickly.

Compression interferes with venous return from the lower extremities and pelvic vessels, causing the patient to feel dizzy and faint, also known as *supine hypotension*.



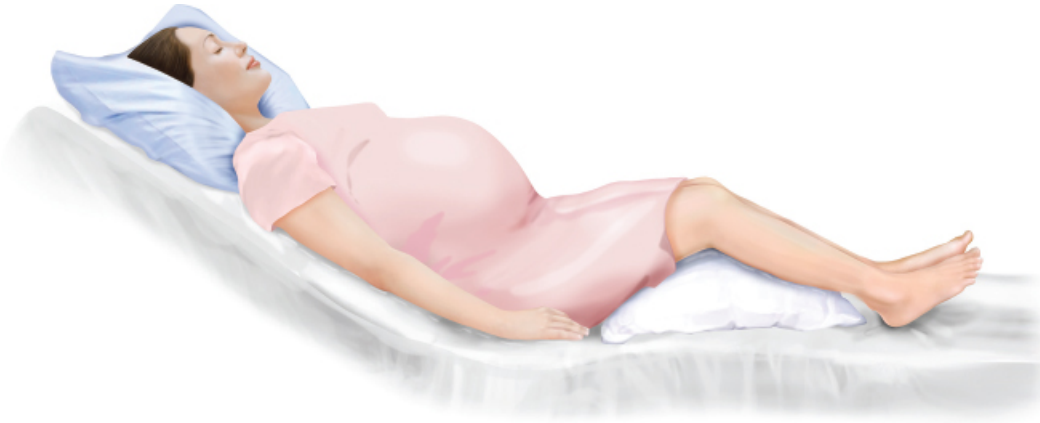

FIGURE 26-9. Semi-sitting position of the pregnant person for examination.

Examining Equipment

Make your touch and hand motions comforting as you examine the pregnant woman. Warm your hands and use firm yet gentle palpation rather than abrupt pressure or kneading. When possible, keep your fingers flattened together in smooth continuous contact with the skin on the abdominal surface. The palmar surfaces of your fingertips are the most sensitive.

Before beginning the examination, gather the equipment listed in [Box 26-3](#).

Box 26-3. Equipment for Examining the Pregnant Woman

- *Gynecologic speculum and lubrication:* Due to vaginal wall relaxation during pregnancy, a larger-than-usual speculum may be needed in multiparous patients.
- *Sampling materials:* Because of the increased vascularity of vaginal and cervical structures, the cervical brush may cause bleeding that interferes with Pap smear samples, so the “broom” sampling device is preferred during pregnancy. Use additional swabs as needed to screen for STIs, group B strep, and wet mount preparations.
- *Tape measure:* A plastic or paper tape measure is used to assess the size of the uterus after 20 gestational weeks.
- *Doppler fetal monitor and gel:* A Doppler is a handheld device that is applied externally to the gravid abdomen to assess fetal heart tones after 10 weeks’ gestation.



Handheld Doppler monitor.

General Inspection

Assess the general health, emotional state, nutritional status, and neuromuscular coordination of the patient as she walks into the room and moves onto the examining table.

Height, Weight, and Vital Signs

Measure the height and weight. Calculate the body mass index (BMI) at the first prenatal visit with standard tables, using 19 to 25 as normal.

Weight loss due to nausea and vomiting that exceeds 5% of prepregnancy weight is considered excessive, representing *hyperemesis gravidarum*, and can lead to adverse pregnancy outcomes.

Measure the blood pressure at every visit. Blood pressure parameters in pregnancy follow the recommendations of the Eighth Joint National Committee (JNC8) (see p. 1143).²⁰ Baseline prepregnancy readings are important for determining the patient's usual range. In the second trimester,

blood pressure normally drops below the nonpregnant state. Hypertensive disorders affect 5% to 10% of all pregnancies and can affect virtually every organ system so all elevations in blood pressure must be closely monitored.²¹

Gestational hypertension is systolic blood pressure (SBP) >140 mm Hg or diastolic blood pressure (DBP) >90 mm Hg first documented after 20 weeks, without proteinuria or other evidence of preeclampsia, that resolves by 12 weeks postpartum.

Hypertension can be both an independent diagnosis and a marker of preeclampsia (Box 26-4). Preeclampsia increases cardiovascular disease risk eight- to ninefold in women with preeclampsia giving birth before 34 weeks' gestation.²⁰

Box 26-4. Definition of Preeclampsia

SBP \geq 140 or DBP \geq 90 after 20 weeks on two occasions at least 4 hours apart in a woman with previously normal BP or BP \geq 160/110 confirmed within minutes *and* proteinuria \geq 300 mg/24 hours, protein to creatinine ratio \geq 0.3, or dipstick 1+;

OR

New-onset hypertension without proteinuria and any of the following: thrombocytopenia (platelets $<$ 100,000/ μ L), impaired liver function (liver transaminase levels more than twice normal), new renal insufficiency (creatinine $>$ 1.1 mg/dL or doubles in the absence of renal disease), pulmonary edema, or new-onset cerebral or visual symptoms.²⁰

Count the respiratory rate, which should remain normal throughout pregnancy.

Chronic hypertension is SBP >140 or DBP >90 that predates pregnancy or is diagnosed in the first 20 weeks' gestation. Chronic hypertension affects almost 2% of U.S. births.²¹

Dyspnea accompanied by increased respiratory rate, cough, crackles, or respiratory distress points to possible infection, asthma, pulmonary embolus, or peripartum cardiomyopathy.

Head and Neck

Face the seated patient and inspect the head and neck, paying particular attention to the following features:

Face. Irregular brownish patches around the forehead, cheeks, nose, and jaw are known as *chloasma* or **melasma**, the “mask of pregnancy,” a normal skin finding during pregnancy.

Facial edema after 20 gestational weeks is suspicious for preeclampsia and should be investigated.

Hair. Hair may become dry, oily, or sparse during pregnancy; mild hirsutism on the face, abdomen, and extremities is also common.

Localized patches of hair loss should not be attributed to pregnancy (though postpartum hair loss is common).

Anemia may cause conjunctival pallor.

Eyes. Assess the conjunctivae and sclera for signs of pallor and jaundice.

Nose. Inspect the mucous membranes and septum. Nasal congestion and nose bleeds are more common during pregnancy due to vascular congestion from increased circulating blood volume.

Erosions and perforations of the nasal septum may represent use of intranasal cocaine.

Mouth. Examine the teeth and gums. Gingival enlargement with bleeding is common during pregnancy.

Dental problems are associated with poor pregnancy outcomes, so initiate prompt dental referrals for tooth and gum pain or infections.

Thyroid gland. Modest symmetric enlargement caused by glandular hyperplasia and increased vascularity is normal on inspection and palpation.¹

Thyroid enlargement, goiters, and nodules are abnormal and require investigation.

Thorax and Lungs

Inspect the thorax for contours and breathing patterns. Percuss to observe diaphragmatic elevation that may be seen as early as the first trimester. Auscultate for clear breath sounds without wheezes, rales, or rhonchi.

Heart

Palpate the apical impulse, which may be rotated upward and to the left toward the fourth intercostal space by the enlarging uterus.

See also Chapter 16, Cardiovascular System, pp. 492–494.

Auscultate the heart. Listen for a *venous hum* or a continuous *mammary souffle* (“a puff of air,” pronounced *soo-fuhl*) often found during pregnancy due to increased blood flow through the breast vasculature. The mammary souffle is commonly heard during late pregnancy or lactation, is strongest in the second or third intercostal space at the sternal border bilaterally, and is typically both systolic and diastolic, though only the systolic component may be audible. There may be increased splitting of S₁ due to increased circulating blood volume and 90% of patients will have an audible systolic murmur.

Assess dyspnea and signs of heart failure for possible peripartum cardiomyopathy, particularly in the late stages of pregnancy.

Auscultate for murmurs.

Murmurs may signal anemia but may also be related to the physiologic increase in circulating blood volume. A diastolic murmur in pregnancy is never normal and should be investigated further.

Breasts

The breast examination is similar to that of a nonpregnant woman but with some notable differences.

See also Chapter 18, Breasts and Axillae, pp. 597–603.

Inspect the breasts and nipples for symmetry and color. Normal changes include a marked venous pattern, darkened nipples and areolae, and

prominent Montgomery glands which typically resolve postpartum (Fig. 26-10).

Inverted nipples need attention at the time of birth if breastfeeding is planned.

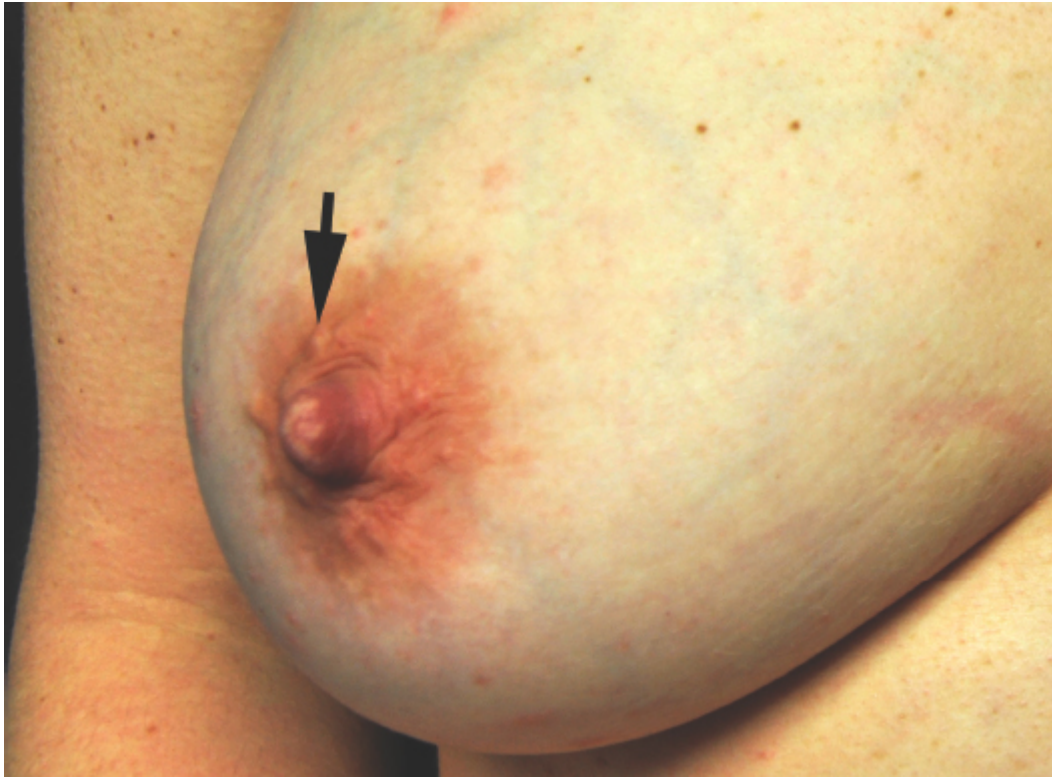

FIGURE 26-10. Hypertrophic areolar sebaceous glands (Montgomery glands). These can be seen in up to 36% of pregnant women and typically resolve postpartum. (From Kroumpouzos G. *Text Atlas of Obstetric Dermatology*. Wolters Kluwer; 2014, Fig. 7-1.)

Palpate for masses and axillary lymph nodes. Normal breasts may be tender and nodular during pregnancy.

Pathologic masses may be difficult to isolate but warrant immediate attention. Severe focal tenderness with erythema in mastitis requires immediate treatment.

Bloody or purulent discharge should not be attributed to pregnancy.

Compress each nipple between your thumb and index finger; colostrum may express from the nipples during later trimesters. Reassure the patient that this

is normal and that she may also experience “*let down*,” a spontaneous mild leakage often accompanied by a cramping sensation in the breast during a hot shower or orgasm in the third trimester.

Abdomen

For the abdominal examination, help the patient move into a semi-sitting position with knees flexed (see Fig. 26-9).

Inspect the abdomen for striae, scars, size, shape, and contour. Purplish *striae* and a *linea nigra* are normal in pregnancy (see Fig. 26-2).

Cesarean scars on the abdomen may not match the orientation of the scar on the uterus, which is important when evaluating whether vaginal delivery is appropriate after cesarean section.

Palpate the abdomen for:

- *Organs and masses.* The mass of the gravid uterus is expected.
- *Fetal movement.* The examiner can usually feel movements externally after 24 gestational weeks; the mother can usually feel these by 18 to 24 weeks. The maternal sensation of fetal movement is traditionally known as “**quickening**.”

If fetal movement is not felt after 24 weeks, consider a miscalculation of gestational age, fetal death or severe morbidity, or false pregnancy. Confirm fetal health and gestational age with an ultrasound.

- *Uterine contractility.* Irregular uterine contractions occur as early as 12 weeks and may be triggered by external palpation during the third trimester. During contractions, the abdomen feels tense or firm to the examiner, obscuring the palpation of fetal parts; after the contraction, the palpating fingers sense the relaxation of the uterine muscle.

Before 37 weeks, regular uterine contractions with or without pain and bleeding are abnormal, suggesting preterm labor.

- *Measure the fundal height* if gestational age is >20 weeks, when the fundus should reach the umbilicus. With a plastic or paper tape measure,

locate the pubic symphysis and place the “zero” end of the tape measure where you can firmly feel that bone (Fig. 26-11). Then extend the tape measure to the very top of uterine fundus and note the number of centimeters measured. Though subject to error between 16 and 36 weeks, measurement of the **fundal height** in centimeters should roughly equal the number of weeks of gestation. This widely used technique may underdetect newborns who are small for gestational age.^{22–24}

If fundal height is *4 cm larger* than expected, consider multiple gestation, a large fetus, extra amniotic fluid, or uterine leiomyoma. If fundal height is *4 cm smaller* than expected, consider low-level amniotic fluid, missed abortion, intrauterine growth retardation, or fetal anomaly. These conditions should be investigated by ultrasound.



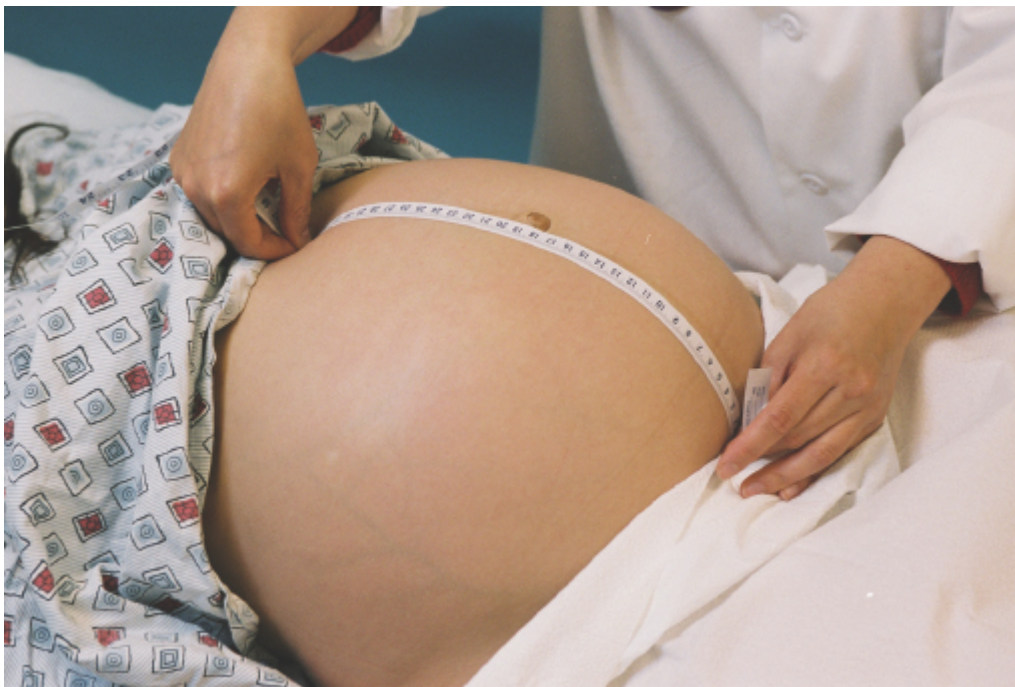

FIGURE 26-11. Measuring the fundal height from the pubic symphysis to the top of the uterine fundus using a tape measure.

- *Auscultate the fetal heart tones.* The Doppler fetal monitor is the standard instrument for measuring **fetal heart tones**, which is normally audible as early as 10 to 12 weeks' gestation. Detection of fetal heart tones may be slightly delayed in patients who are obese.

Inaudible fetal heart tones may indicate fewer weeks of gestation than expected, fetal demise, false pregnancy, or observer error; inability to locate the FHR should always be investigated with formal ultrasound.

- *Location.* From 10 to 18 weeks' gestation, the fetal heart tones are located along the midline of the lower abdomen. After that time, the fetal heart tones are best heard over the back or chest and depend on fetal position; the Leopold maneuvers can help identify the position. (See Special Techniques, pp. 1102–1104.)

After 24 weeks, auscultation of more than one fetal heart tone in different locations with varying rates suggests multiple gestation.

- *Rate.* The *FHR* ranges between 110 and 160 beats per minute (BPM). A heart rate of 60 to 90 BPM is usually maternal, but an adequate FHR should be confirmed.

Sustained dips in FHR, or “*decelerations*,” have a wide differential diagnosis but always warrant investigation, at least by formal FHR monitoring.

- *Rhythm.* FHR should vary 10 to 15 BPM from second to second, especially later in the pregnancy. After 32 to 34 weeks, the FHR should become more variable and increased with fetal activity. This subtlety can be difficult to assess with a Doppler but can be tracked with an FHR monitor if any questions arise.

Lack of beat-to-beat variability is difficult to discern with a handheld Doppler, so this finding warrants formal FHR monitoring.

Genitalia

For this portion of the examination, the patient will need to be supine with her feet placed in foot rests. Assemble the needed equipment in advance and minimize the time she spends in this position to avoid dizziness and hypotension from uterine compression of the major abdominal vessels.

External Genitalia.

Inspect the external genitalia. Relaxation of the vaginal introitus and enlargement of the labia and clitoris are normal changes of pregnancy. In multiparous women, scars from perineal lacerations or episiotomy incisions may be present.

Inspect for labial varicosities, cystoceles, rectoceles, and any lesions or sores.

Labial varicosities that arise during pregnancy can become tortuous and painful. Cystoceles and rectoceles may be pronounced due to the muscle relaxation of pregnancy. Lesions and sores occur with herpes simplex infection.

See also Chapter 21, Female Genitalia, pp. 708–714.

Palpate the Bartholin and Skene glands for tenderness and cysts.

Internal Genitalia.

Prepare for both a speculum and bimanual examination.

Speculum Examination. Relaxation of the perineal and vulvar structures during pregnancy may minimize, but not eliminate, discomfort from the speculum examination. The increased vascularity of vaginal and cervical structures promotes friability, so insert and open the speculum gently to prevent tissue trauma and bleeding. During the third trimester, perform this examination only when necessary as descent of the fetal parts into the pelvis can make the examination very uncomfortable.

- *Inspect the cervix for color, shape, and closure.* Typically, the external os in a nulliparous cervix appears as a circular dot, and in a parous cervix more like an arc or “slit-like.” A parous cervix may also look irregular due to healed lacerations from prior deliveries (Fig. 26-12). The inner portion of the cervix everts slightly during pregnancy, called *ectropion*, and appears as a glandular friable darker pink or red area inside the os.

A pink cervix suggests a nonpregnant state. Cervical erosion, erythema, discharge, or irritation suggests cervicitis, and warrants investigation for STIs.

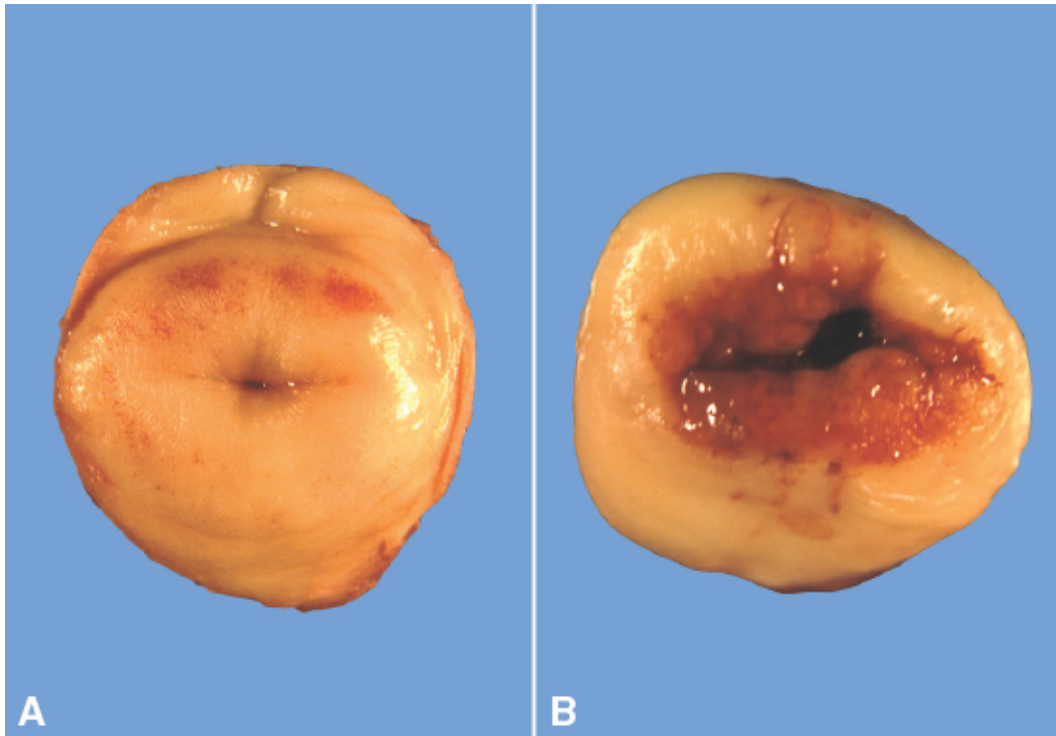

Figure 26-12. Typically, the external os in a nulliparous cervix appears as a circular dot (A), and in a parous cervix, the opening is wider and more slit-like and gaping (B). (From Reichert RA. *Diagnostic Gynecologic and Obstetric Pathology*. Wolters Kluwer; 2012, Fig. 3-1.)

- *Perform a Pap smear if indicated, and collect other vaginal specimens such as STI cultures, wet mount samples, or group B strep swabs as appropriate.*
- *Inspect the vaginal walls as you withdraw the speculum. Check for color, relaxation, rugae, and discharge. Normal findings include bluish color, deep rugae, and increased milky white discharge, or *leukorrhea*.*

Investigate abnormal vaginal discharges for possible candida or bacterial vaginosis, which can affect pregnancy outcome.

Bimanual Examination. Performing the bimanual examination is often easier during pregnancy due to pelvic floor relaxation. Avoiding sensitive urethral structures, insert two lubricated fingers into the introitus, palmar side down, with slight pressure downward on the perineum. Maintaining downward pressure on the perineum, gently turn the fingers palmar side up.

Cervix. Because of softening during pregnancy, or *Hegar sign* (see [Fig. 26-7](#)), the cervix may be difficult to identify. If there are nabothian cysts or healed lacerations from prior deliveries, the cervix may feel irregular.

- *Estimate cervical length.* Palpate the lateral surface of the cervical tip to the lateral fornix. Prior to 34 to 36 weeks' gestation, the cervix should retain its initial length of 3 cm or greater.
- *Palpate the cervical os.* This may be easier if the patient moves her heels as close to her buttocks as possible, which shortens the vagina, and places her closed fists under her buttocks to tip the pelvis upward, which makes posterior cervixes easier to palpate. The *external os* may be open to admit a fingertip in multiparous women. The *internal os*, the narrow passage between the endocervical canal and the uterine cavity, should be closed until late pregnancy, regardless of parity. The internal os may only be palpable by reaching behind or past the fetal parts.

Cervical opening or shortening (cervical effacement**) prior to 37 weeks may indicate preterm labor.**

- As with the speculum examination, in late pregnancy, examine the cervix only when necessary because palpation is very uncomfortable. Warn patients that it may cause cramping and pressure.

Uterus. With your internal fingers placed at either side of the cervix and the external hand on the patient's abdomen, use the internal fingers to gently lift the uterus upward toward the abdominal hand. Capture the fundal portion of the uterus between your two hands and assess the uterine size, keeping in mind the contours of the gravid uterus at various gestational intervals, depicted in [Figure 26-3](#). Palpate for shape, consistency, and position.

An irregularly shaped uterus suggests uterine leiomyomata, or fibroids, or a bicornuate uterus, one with two distinct cavities separated by a septum.

Adnexa. *Palpate the right and left adnexa.* The corpus luteum may be palpable as a small nodule on the affected ovary during the first weeks after conception. After the first trimester, adnexal masses become difficult to feel.

Adnexal tenderness or masses early in gestation require ultrasound evaluation to rule out ectopic pregnancy. Acute pelvic inflammatory disease is rare in pregnancy, especially after the first trimester, because the adnexa are sealed by the gravid uterus and mucus plug.

Pelvic floor. Evaluate pelvic floor strength as you withdraw your examining fingers.

Anus, Rectum, and Rectovaginal Septum

Inspect for external hemorrhoids. If present, note their size, location, and any evidence of thrombosis.

Hemorrhoids often become engorged late in pregnancy; they may be painful, bleed, or thrombose.

The rectal examination is not standard in prenatal care unless there are concerning symptoms like rectal bleeding or masses or conditions that compromise the rectovaginal septum. Rectal examination may help you assess the size of a retroverted or retroflexed uterus, but transvaginal ultrasound provides superior information.

Extremities

Ask the patient to resume sitting or to lie on her left side. Inspect the legs for varicose veins.

Varicose veins may begin or worsen during pregnancy.

Palpate the extremities for edema in the pretibial, ankle, and pedal distributions. Although several scales exist based on the extent of edema or the time it takes for a skin indentation to rebound, it is more prudent to describe and record your observation as you would any skin examination finding. Physiologic edema is common in advanced pregnancy, during hot weather, and in women who stand for long periods of time due to decreased venous return from the lower extremities.

Unilateral severe edema with calf tenderness warrants prompt evaluation for DVT. Hand or facial edema after 20 gestational

weeks is nonspecific for preeclampsia but should be investigated.^{25,26}

Elicit the *knee* and *ankle deep tendon reflexes*.

Hyperreflexia may signal cortical irritability from preeclampsia, but clinical accuracy is variable.

SPECIAL TECHNIQUES

Leopold Maneuvers

Leopold maneuvers are used to determine the fetal position in the maternal abdomen beginning in the second trimester; accuracy is greatest after 36 weeks' gestation (Fig. 26-13).²⁷ Although less accurate for assessing fetal growth,²⁸ these examination findings help determine readiness for vaginal delivery by assessing:

Common deviations include *breech presentation* (when parts other than the head, such as buttocks or foot, present at the maternal pelvis), and lack of engagement of the presenting part in the maternal pelvis at term. If discovered prior to term, breech presentations may sometimes be corrected by rotational maneuvers.

- Upper and lower fetal pole, namely, the proximal and distal fetal parts
- Maternal side where the fetal back is located

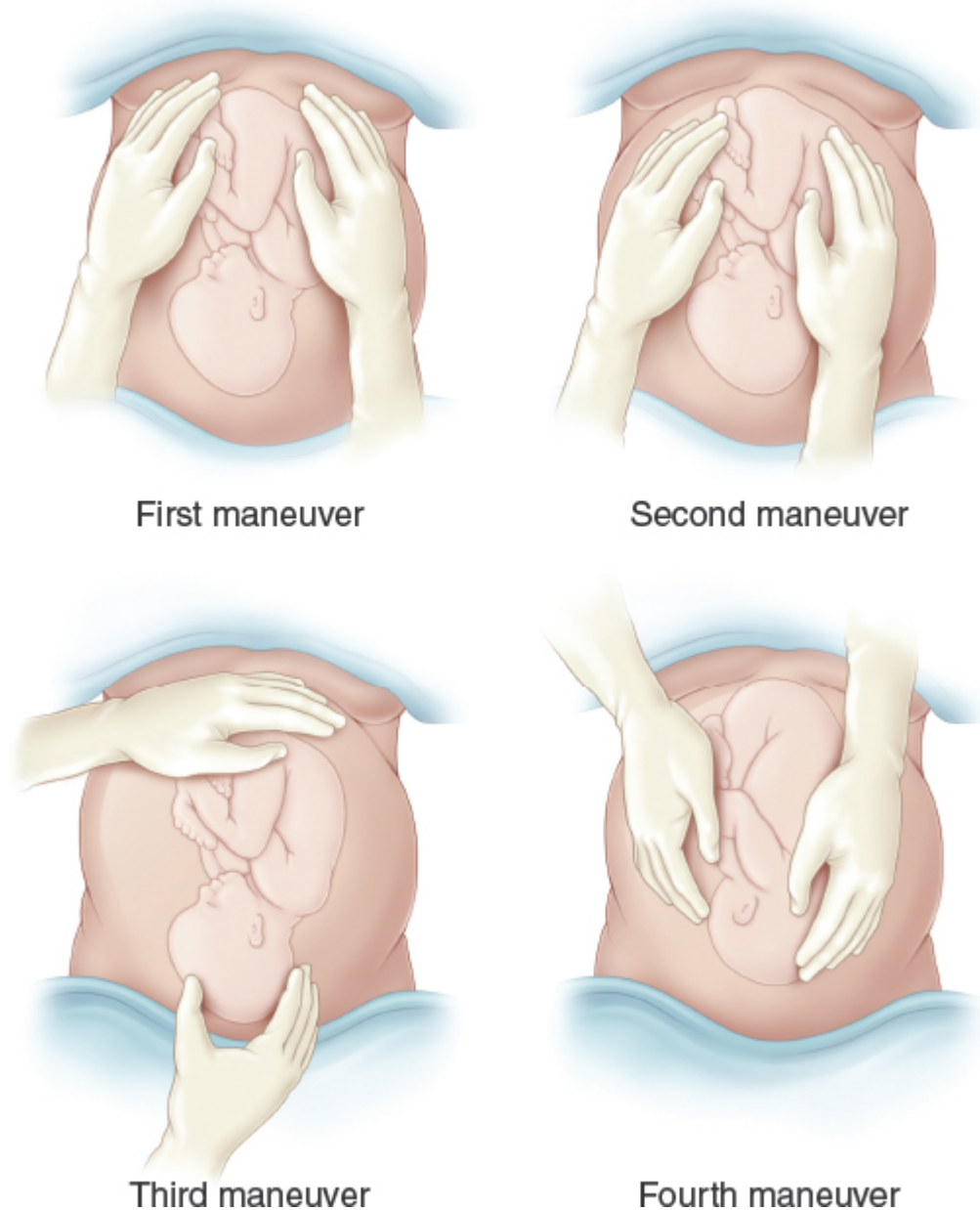

FIGURE 26-13. Leopold maneuvers for determining fetal position after 36 weeks' gestation. (From Casanova R. *Beckmann and Ling's Obstetrics and Gynecology*. 8th ed. Wolters Kluwer; 2019, [Fig. 9-7.](#))

- Descent of the presenting part into the maternal pelvis
- Extent of flexion of the fetal head
- Estimated size and weight of the fetus (an advanced skill that will not be addressed further here)

It is important to note that all findings are not truly diagnostic, and as such ultrasound may be required to conclusively determine the fetal position.

First Maneuver (Upper Fetal Pole).

Stand at the woman's side, facing her head. Palpate the uppermost part of gravid uterus gently, with the fingertips together, to determine what fetal part is located at the fundus, which is the "upper fetal pole" (Fig. 26-14).

The fetal buttocks are usually at the upper fetal pole; they feel firm but irregular, and less globular than the head. The fetal head feels firm, round, and smooth. Occasionally, neither part is easily palpated at the fundus, as when the fetus is in a transverse lie.



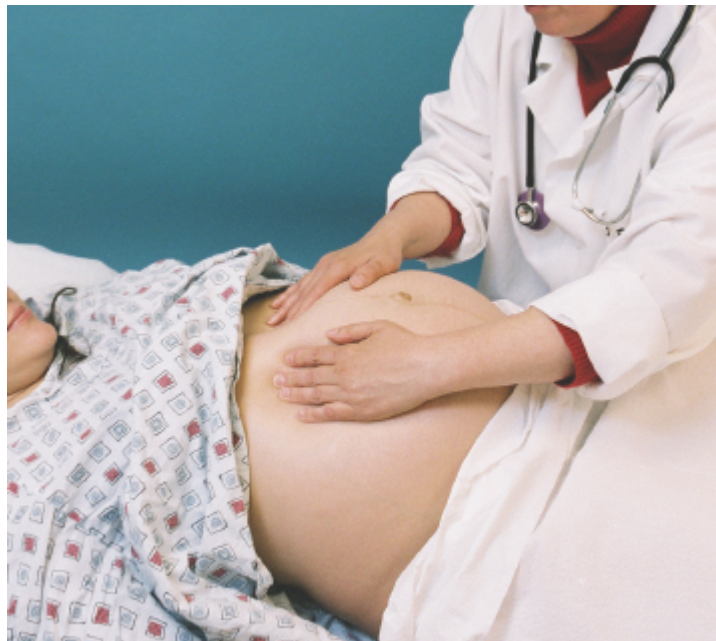

FIGURE 26-14. First Leopold maneuver: determination of what is in the fundus. (From Weber JR, Kelley JH. *Health Assessment in Nursing*. 6th ed. Wolters Kluwer; 2018, Fig. 29-13.)

Second Maneuver (Sides of the Maternal Abdomen).

Place one hand on each side of the woman's abdomen, capturing the fetal body between them (Fig. 26-15). Steady the uterus with one hand and palpate the fetus with the other, looking for the back on one side and extremities on the other.

By 32 weeks' gestation, the fetal back has a smooth, firm surface as long or longer than the examiner's hand. The fetal arms and legs feel like irregular bumps. The fetus may kick if awake and active.



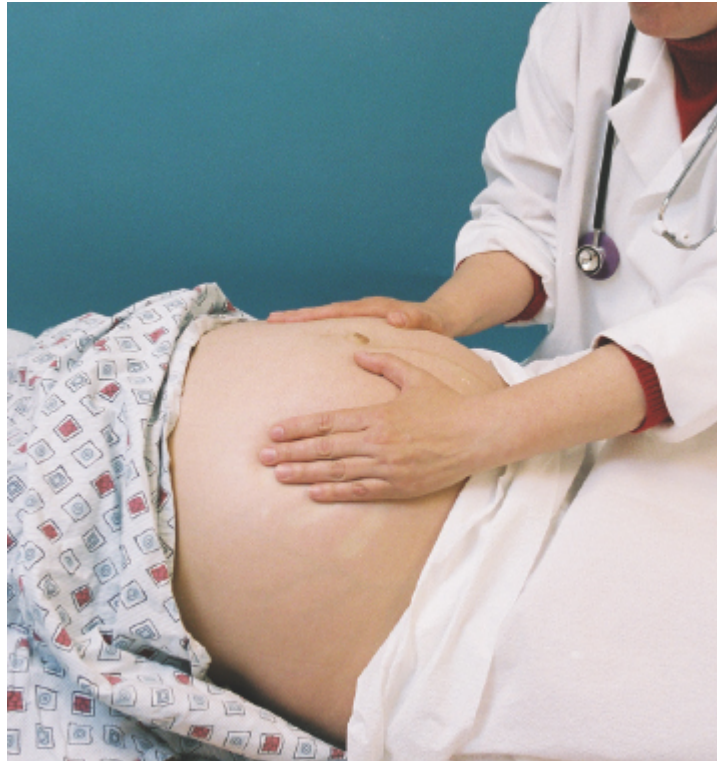

FIGURE 26-15. Second Leopold maneuver: evaluation of the fetal back and extremities.
(From Weber JR, Kelley JH. *Health Assessment in Nursing*. 6th ed. Wolters Kluwer; 2018, Fig. 29-14.)

Third Maneuver (Lower Fetal Pole and Descent into Pelvis).

Place the flat palmar surfaces of the fingertips on the fetal pole just above the pubic symphysis ([Fig. 26-16](#)). Palpate the presenting fetal part for texture and firmness to distinguish the head from the buttock. Judge the descent, or engagement, of the presenting part into the maternal pelvis.

Again, the fetal head feels very firm and globular; the buttocks feel firm but irregular, and less globular than the head. In a *vertex* or *cephalic* presentation, the fetal head is the presenting part. If the most distal part of the lower fetal pole cannot be palpated, it is usually engaged in the pelvis. If you can depress the tissues over the maternal bladder without touching the fetus, the presenting part is proximal to your fingers.



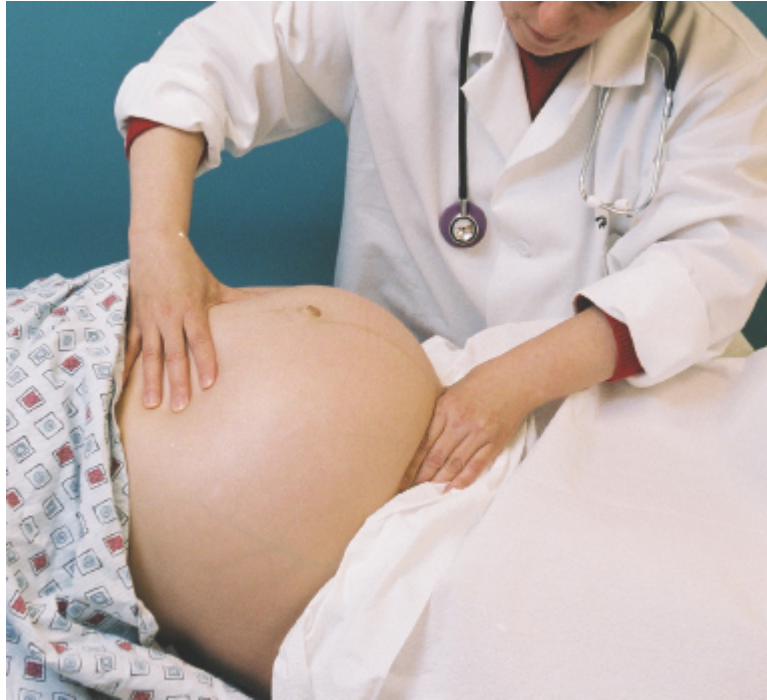

FIGURE 26-16. Third Leopold maneuver: palpation of the presenting part above the symphysis. (From Weber JR, Kelley JH. *Health Assessment in Nursing*. 6th ed. Wolters Kluwer; 2018, Fig. 29-15.)

Fourth Maneuver (Flexion of the Fetal Head).

This maneuver assesses the flexion or extension of the fetal head, presuming that the fetal head is the presenting part in the pelvis. Facing the woman's feet, with your hands positioned on either side of the gravid uterus, identify the fetal front and back sides (Fig. 26-17). Using one hand at a time, slide your fingers down each side of the fetal body until you reach the "cephalic prominence," that is, where the fetal brow or occiput juts out.

If the cephalic prominence juts out along the line of the fetal back, the head is extended. If the cephalic prominence juts out along the line of the fetal anterior side, the head is flexed.



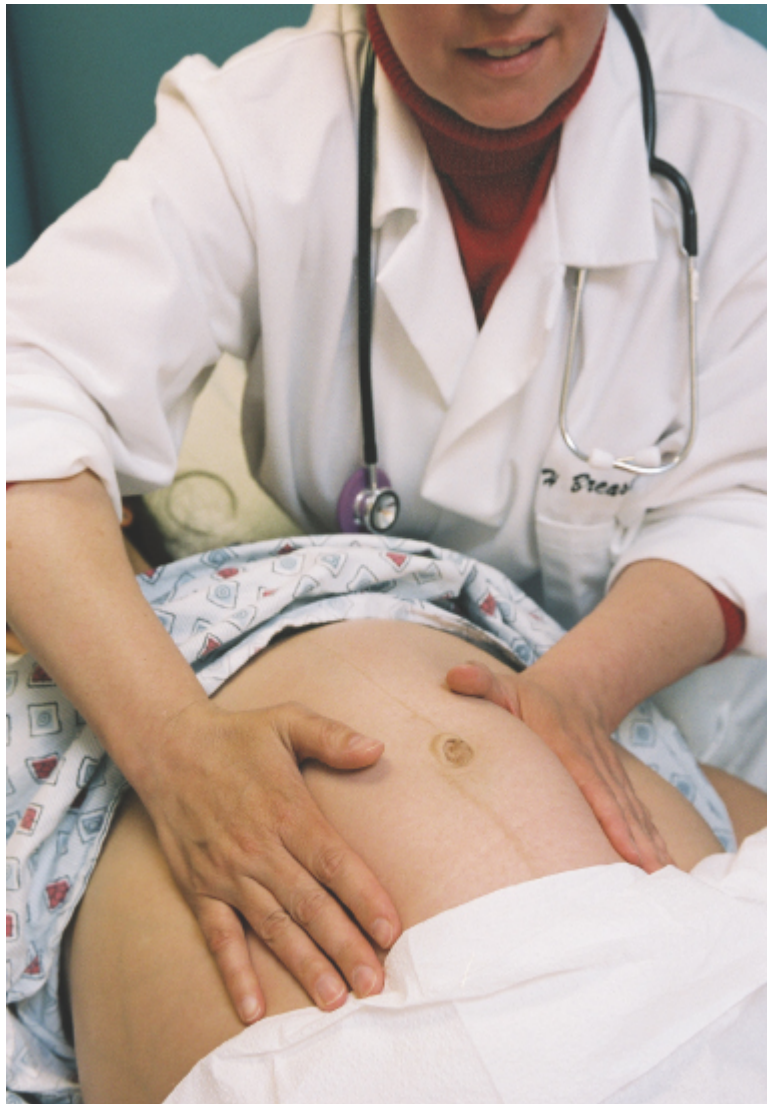

FIGURE 26-17. Fourth Leopold maneuver: determination of the direction and degree of flexion of the head. (From Weber JR, Kelley JH. *Health Assessment in Nursing*. 6th ed. Wolters Kluwer; 2018, Fig. 29-16.)

RECORDING YOUR FINDINGS

Typically, the record for a pregnant patient follows a standard order: age, Gs and Ps, weeks of gestation, means of determining gestational age (ultrasound vs. LMP), followed by chief complaint, chief pregnancy complications, then important history and examination findings. Two sample write-ups are given below.

See nomenclature for pregnancy outcomes p. 1091.

Recording the Physical Examination of the Pregnant Woman

“32-year-old G3P1102 at 18 weeks’ gestation by LMP presents to establish prenatal care. Pregnancy complicated by closely spaced pregnancies, prior iatrogenic preterm birth for preeclampsia, and prior cesarean delivery. Patient does not yet note fetal movement; denies contractions, vaginal bleeding, and leakage of fluids. On external examination, low-transverse cesarean scar is evident; fundus is palpable just below umbilicus. On internal examination, cervix is open to fingertip at the external os but closed at the internal os; cervix is 3 cm long; uterus enlarged to size consistent with 18-week gestation. Speculum examination shows leukorrhea with positive Chadwick sign. FHR by Doppler is between 140 and 145 BPM.”

OR

“21-year-old G1P0 at 33 weeks’ gestation as determined by 19-week ultrasound presents with chief complaint of decreased fetal movement. Pregnancy complicated by rare prenatal visits and homelessness. Patient reports minimal fetal movement over the last 24 hours; denies contractions, vaginal bleeding, or leakage of fluid. On external exam, a nontender gravid abdomen with no scars is noted; fundus is measured at 32 cm; fetus is vertex but not engaged in pelvis by Leopold maneuvers. On internal examination, cervix is closed, long, and high; speculum examination shows thin gray discharge with clue cells on wet mount. FHT by Doppler are between 155 and 160 BPM.”

These findings describe the examination of a healthy pregnant woman at 18 weeks’ gestation.

These findings describe the examination of a more complex presentation of a pregnant woman at 33 weeks’ gestation.

HEALTH PROMOTION AND COUNSELING: EVIDENCE AND RECOMMENDATIONS

Important Topics for Health Promotion and Counseling

- Nutrition
- Weight gain
- Exercise and physical activity
- Substance use including tobacco, alcohol, and illicit drugs
- Intimate partner violence screening
- Screening for perinatal depression
- Immunizations
- Prenatal laboratory screening
- Genetic testing and aneuploidy screening
- Prenatal supplementation
- Unintended pregnancy

Nutrition

Evaluate the nutritional status of the pregnant woman during the first prenatal visit. Assess for inadequate nutrition as well as for obesity.

- *Take a diet history.* What does she typically eat for each meal? How often does she eat? Does she have nausea that limits her eating? Does she have any history of conditions that affect food intake like diabetes, eating disorders, or past bariatric surgery?
- *Review the BMI and laboratory findings.* Measure height and weight, then calculate the BMI; note that later in pregnancy, the BMI reflects the gravid uterus. The hematocrit is a screen for anemia, which may reflect nutritional deficiency, underlying clinical issues, or the expected hemodilution seen later in pregnancy.
- *Caution pregnant women about foods to avoid.* Pregnant women are especially vulnerable to listeriosis. To help prevent listeriosis, the

American College of Obstetricians and Gynecologists (ACOG)²⁹ encourages pregnant women to avoid:

- Unpasteurized milk and foods made with unpasteurized milk
- Raw and undercooked seafood, eggs, and meat
- Refrigerated paté, meat spreads, and smoked salmon
- Hot dogs, luncheon meats, and cold cuts unless served steaming hot
- *Regarding fish and shellfish*, some nutrients like omega-3 fatty acids and dehydroepiandrosterone (DHEA) may enhance fetal brain development. For pregnant and breastfeeding women, ACOG recommends two to three servings a week of selected fish and shellfish. Intake should include 8 to 12 oz a week of fish lower in mercury such as salmon, shrimp, pollock, tuna (light canned), tilapia, catfish, and cod. White tuna consumption should be limited to 6 oz a week. Pregnant women should avoid fish higher in mercury like tilefish, shark, swordfish, and king mackerel.^{30,31}

Make a nutritional plan. Review goals for weight gain that are tailored to the woman's BMI. Weight gain recommendations are incorporated into the Pregnancy Weight Gain Calculator and Super Tracker at the user-friendly ChooseMyPlate.gov website (<http://www.choosemyplate.gov/pregnancy-weight-gain-calculator>). This calculator displays the daily recommended intake of each of the five food groups for each trimester.³² Calculations of these amounts are based on the woman's height, prepregnancy weight, due date, and levels of weekly exercise. Small frequent meals may help with mild nausea. Consider a team-based approach involving dietitians or behavioral health specialists in complex cases such as gestational diabetes mellitus (GDM) or eating disorders.

Weight Gain

Weight gain should be closely monitored during pregnancy as poor birth outcomes are associated with both excessive and inadequate weight gain. Ideally, women should begin pregnancy with a BMI as close to the normal range as possible. Women with a normal BMI should gain 25 to 35 lb during

pregnancy. In 2013, ACOG affirmed the revised 2009 weight gain recommendations by the National Institute of Medicine ([Box 26-5](#)).^{33,34}

Obtain weights at each visit and plot the results on a graph so that they are easy for you and your patient to review and discuss.

Box 26-5. Recommendations for Total and Rate of Weight Gain during Pregnancy, by Prepregnancy BMI, 2009³⁴

Prepregnancy BMI^a	Total Weight Gain (Range in pounds)	Rates of Weight Gain Second and Third Trimesters (pounds/week)	Mean Range
Underweight, or <18.5	28–40	1	1.0–1.3
Normal weight, or 18.5–24.9	25–35	1	0.8–1.0
Overweight, or 25.0–29.9	15–25	0.6	0.5–0.7
Obese, or >30.0	11–20	0.5	0.4–0.6

^aTo calculate BMI, go to Calculate Your Body Mass Index, National Heart, Lung, and Blood Institute at http://www.nhlbi.nih.gov/health/educational/lose_wt/BMI/bmicalc.htm.

Exercise and Physical Activity

Physical activity during pregnancy has a number of psychological benefits and reduces risk of excessive gestational weight gain, GDM, preeclampsia, preterm birth, varicose veins, and deep vein thrombosis (DVT).³⁵ It may reduce the length of labor and complications during delivery. In contrast, excess activity is associated with low birth weight, so educating your patients about recommended guidelines is important, especially because evidence suggests that physical activity levels in pregnant U.S. women are relatively low.³⁶

ACOG recommends that pregnant women should engage in ≥ 30 minutes of moderate exercise on most days of the week unless there are contraindications.³⁷ Women initiating exercise during pregnancy should be

cautious and consider programs developed specifically for pregnant women. Water-based exercises can temporarily help alleviate musculoskeletal aches, but immersion in hot water should be avoided. After the first trimester, women should avoid exercise in the supine position, which compresses the inferior vena cava and can cause dizziness and decreased placental blood flow. Because the center of gravity shifts in the third trimester, advise against exercises that cause loss of balance. Contact sports or activities that risk abdominal trauma are contraindicated throughout pregnancy. Pregnant women also should avoid overheating, dehydration, and any exertion that causes notable fatigue or discomfort.

Substance Use including Tobacco, Alcohol, and Illicit Drugs

Women should abstain from substance abuse during pregnancy. [Provide universal screening, which can uncover subtle issues, and address these topics in a neutral and constructive manner.](#) Incarceration, confrontation, and criminalization of substance abuse have all been shown to worsen outcomes of pregnancy for women and their children.

Tobacco.

Tobacco use increases the risk of spontaneous abortion, fetal death, and fetal digit anomalies. Cessation is the goal, but any decrease in use is favorable. [Tobacco use is implicated in 13% to 19% of all low-birth-weight babies and many other poor pregnancy outcomes, including a twofold risk of placenta previa, placental abruption, and preterm labor.](#)^{38,39}

Alcohol.

No safe dose of alcohol has been established. ACOG strongly recommends that women abstain throughout pregnancy.⁴⁰ To promote abstinence, make use of the numerous ACOG and CDC resources,⁴¹ professional counseling, inpatient treatment, and Alcoholics Anonymous. [Fetal alcohol syndrome, the neurodevelopmental sequelae of alcohol exposure during fetal development, is the leading cause of preventable mental disability in the United States.](#)

Illicit Drugs.

Illegal drugs have significant detrimental effects on fetal development; pregnant women with addiction should be referred for treatment immediately

and screened for HIV and hepatitis C infection.

Abuse of prescription drugs. Ask about the unusual use of narcotics, stimulants, benzodiazepines, and other commonly abused prescription drugs.

Herbal and unregulated supplements. Herbal supplements during pregnancy may harm the developing fetus. Unregulated supplements or vitamins, especially if formulated outside the United States, may contain lead and other toxins. Review and discuss any intake of supplements and consider pregnancy toxicology screening to determine the extent of fetal exposure, particularly for lead.⁴²

Intimate Partner Violence Screening

Pregnancy is a time of increased risk from intimate partner violence. Pre-existing patterns of abuse may intensify from verbal to physical abuse or from mild to severe physical abuse. Up to one in five women experiences some form of abuse during pregnancy, which has been associated with delayed prenatal care, low birth weight, or even death of the mother and fetus.⁴³

ACOG recommends universal screening of all women for domestic violence without regard to socioeconomic status, including pregnant women at the first prenatal visit and at least once each trimester.⁴³ For a direct nonjudgmental approach, ACOG recommends a framing statement and simple questions listed in Box 26-6.

Box 26-6. ACOG Screening Approach for Intimate Partner Violence⁴⁵

Initial Framing Statement

“Because violence is so common in many women’s lives and because there is help available for women being abused, I now ask every patient about domestic violence.”

Screening Questions

- “Within the past year—or since you have been pregnant—have you been hit, slapped, kicked, or otherwise physically hurt by someone?”
- “Are you in a relationship with a person who threatens or physically hurts you?”
- “Has anyone forced you to have sexual activities that made you feel uncomfortable?”

Watch for nonverbal clues of abuse such as frequent last-minute appointment changes, unusual behavior during visits, partners who refuse to leave the patient alone during the visit, and bruises or other injuries. It may take several visits for the patient to admit to being abused due to fear about safety and reprisal.

Once the patient acknowledges abuse, ask about the best way for you to help her. She may set limits on sharing information. Accept her decisions about how to handle her situation safely, with the caveat that if children are involved, you may be required to report harmful behaviors to the authorities. Maintain an updated list of shelters, counseling centers, hotline numbers, and other trusted local referrals (Box 26-7). Plan future appointments at more frequent intervals. Finally, complete as thorough a physical examination as the patient permits and document all injuries on a body diagram.

Box 26-7. National Domestic Violence Hotline

Website: www.thehotline.org
1-800-799-SAFE (7233)
TTY for hearing impaired: 1-800-787-3224

Screening for Perinatal Depression

In 2015, 10.5% of pregnant women reported a prenatal diagnosis of depression and 11.5% reported postpartum depression.⁴⁴ ACOG recommends that clinicians screen women at least once during the perinatal period for depression and anxiety symptoms using a standardized, validated tool.⁴⁵ Additionally, the United States Preventive Services Task Force (USPSTF) recommends that clinicians provide or refer pregnant and postpartum persons who are at increased risk of perinatal depression to counseling interventions (B recommendation).⁴² Commonly used depression screening tools for the pregnant or peripartum adult include the Edinburgh Postnatal Depression Scale (EPDS)^{46,47} or the Patient Health Questionnaire-9 (PHQ-9).⁴⁸

See also Chapter 9, Cognition, Behavior, and Mental Status, p. 263.

The *Edinburgh Postnatal Depression Scale (EPDS)* consists of 10 self-reported items, takes less than 5 minutes to complete, has been translated into 50 different languages, has a low required reading level, and is easy to score. The EPDS includes anxiety symptoms, which are a prominent feature of perinatal mood disorders, and excludes constitutional symptoms of depression, such as changes in sleeping patterns, that are common in pregnancy and the postpartum period. The EPDS has relatively high sensitivity and specificity. Trials of screening for peripartum and postpartum depression have shown a reduction in depression when screening is performed, with most women being referred for treatment with cognitive behavioral therapy (CBT).^{45,49} The *Patient Health Questionnaire 9 (PHQ-9)* is a brief nine-item questionnaire focused on the nine diagnostic criteria for *Diagnostic and Statistical Manual of Mental Disorders*, 4th edition (DSM-IV) depressive disorders. It is one of the most validated tools in mental health and can be a powerful tool to assist clinicians with diagnosing depression and monitoring treatment response).⁴⁵

Immunizations

Given the persistent increase in pertussis infection in the United States, the Centers for Disease Control and Prevention (CDC) Advisory Committee on Immunization Practices and ACOG recommend that Tdap be administered during each pregnancy, ideally at 27 to 36 weeks' gestation, regardless of the prior immunization history.⁵⁰ Caretakers in direct contact with the infant should also receive Tdap. *Inactivated influenza vaccination* is indicated in any trimester during the influenza season.⁵¹ The following vaccines are safe during pregnancy: pneumococcal, meningococcal, and hepatitis B. Hepatitis A, meningococcal polysaccharide and conjugate, and pneumococcal polysaccharide vaccines can be given, if indicated.⁵² The following vaccines are not safe during pregnancy: measles/mumps/rubella, live attenuated influenza, polio, zoster, and varicella. All women should have rubella titers drawn during pregnancy and be immunized after birth if found to be nonimmune.

Prenatal Laboratory Screenings

Routine laboratory testing is recommended in early pregnancy to identify possible conditions which could impact the health of the mother or the

outcome of the pregnancy.⁵³

Rh(D) Incompatibility Screening.

The ABO blood type and Rh(D) type are recommended for all pregnant women. ABO type may be important in the case of urgent transfusion need in late pregnancy or with delivery. This may also be important to communicate to the pediatric provider if there is a risk of ABO incompatibility between the mother and neonate. Rh(D) type is recommended due to the risk of developing isoimmunization in Rh-negative women. Rh(D) isoimmunization increases the risk of fetal anemia, hydrops fetalis, and fetal death.

A type and screen should be sent from the first prenatal visit. If the antibody screen is positive, the antibody should be identified, and a titer obtained. Rh(D) screening is typically performed at the first prenatal visit, at 28 weeks, and at delivery. Women who are Rh-negative should be given anti-D immunoglobulin at 28 weeks' gestation and again within 3 days of delivery to prevent alloimmunization (if the infant is Rh-positive).^{54,55}

Screening for Syphilis.

Rates of syphilis infection are increasing in the United States, with rates in women of reproductive age more than doubling from 2013 to 2017.⁵⁶ Congenital syphilis occurs when *Treponema pallidum*, a spirochete, infects the fetus in utero. Approximately 1 million pregnancies worldwide are affected each year by congenital syphilis infection.⁵⁷ Universal screening is recommended by ACOG⁵⁸ and the CDC,⁵⁹ as identification of infection and appropriate treatment usually prevents adverse outcomes for both mother and infant. Due to the risk of fetal demise with syphilis infection in pregnancy, any woman who gives birth to a stillborn fetus should be tested for syphilis.⁵⁵

ACOG recommends a nontreponemal test, such as the Venereal Disease Research Laboratory (VDRL) test or the Rapid Plasma Reagin (RPR) test. A reactive VDRL or RPR test should be followed up with a treponemal test, such as fluorescent treponemal antibody absorption (FTA-ABS), to confirm the diagnosis of syphilis, as false-positive screening is relatively common in pregnancy. All pregnant women should be screened at the initial prenatal visit. Women who are at high risk of infection (commercial sex work, drug

use, multiple sexual partners, or STI diagnosis during pregnancy) should be re-screened at 28 weeks' gestational age and again at delivery.

Bacteriuria Screening.

ACOG and the Infectious Diseases Society of America both recommend sending a urine culture at the first prenatal visit to screen for asymptomatic bacteriuria in all pregnant women.⁶⁰ High-risk patients include those with history of urinary tract infection (UTI), urinary tract anomalies, diabetes mellitus, hemoglobin S, or preterm labor in the current pregnancy.

A clean-catch urine culture should be sent as a screening test in early pregnancy. Patients with a positive screening urine culture should be treated with antibiotics for 3 to 7 days. For low-risk patients, repeat testing is typically not recommended if the first screening urine culture is negative. High-risk patients may be rescreened at a later point in gestation, though ACOG does specify an optimal timeframe for re-screening. A test of cure should be sent for those patients who were treated for asymptomatic bacteriuria in early pregnancy, typically 1 week after completion of antibiotic therapy.

Hepatitis B Screening.

Determining hepatitis B immunity status is important to identify women who are at risk for hepatitis B infection in pregnancy. Patients who lack immunity to hepatitis B should be vaccinated during pregnancy.⁶¹ Patients who have evidence of hepatitis B infection in pregnancy should be counseled about maternal health risks, including liver dysfunction, cirrhosis, and hepatocellular carcinoma. The risk of mother-to-child transmission is as high as 90% when active and passive immunization is not used.⁶² Patients with active hepatitis B infection in pregnancy are eligible for treatment to decrease viral load and, subsequently, lower the likelihood of in utero maternal-to-child transmission. Patients with positive hepatitis B infection in pregnancy should be identified by the pediatric team in order to treat the neonate with hepatitis B vaccination and hepatitis B immune globulin (HBIG) to prevent vertical transmission.

Hepatitis B surface antigen should be sent for all pregnant women at the first prenatal visit, even if previously vaccinated or tested. Women with positive screening should have further testing for hepatitis B e antigen (HBeAg),

hepatitis B e antibody (anti-HBe), HBV DNA, and aminotransferase levels, which may guide further care and treatment in pregnancy. High-risk patients (multiple sexual partners, STI treatment in pregnancy, injection drug use, or a sexual or household contact with chronic HBV) should be retested at the time of delivery.

HIV Infection Screening.

Human immunodeficiency virus (HIV) screening is recommended by the CDC because HIV is a serious health disorder that can be easily diagnosed, treated, and the cost of screening is low. Universal screening for pregnant women is more effective than risk-based screening to detect unsuspected maternal HIV and to prevent vertical transmission. Certain high-risk populations should be identified, which includes women with injection drug use, those who exchange sex for money or drugs, women with STIs diagnosed in pregnancy, those with multiple sexual partners, certain high HIV-prevalence populations, or a woman with an HIV-infected partner. Treatment with antiretroviral therapy (ART) has significantly reduced the rate of perinatal transmission, with maternal-to-child transmission rates now <2% with the combination of universal screening and prophylactic ART administration.⁶³ Due to the risk of maternal-to-child transmission of untreated HIV in pregnancy, ACOG, the USPSTF (A recommendation), CDC, and the Department of Health & Human Services recommend all women be screened for HIV in pregnancy, regardless of screening in previous pregnancies.

HIV antibody testing with a fourth-generation HIV-1/HIV-2 immunoassay should be sent as permitted by local and state regulations (e.g., some states require verbal consent for HIV testing). If the screen is positive, confirmatory testing with an HIV-1/HIV-2 antibody differentiation immunoassay is performed, along with a plasma HIV RNA level.⁶⁴ HIV screening should be performed at the initial prenatal visit, with patient refusal of HIV testing documented in the health record (i.e., an “opt-out” approach). High-risk populations should be re-screened in the third trimester, ideally before 36 weeks’ gestation per ACOG guidelines. For women who were not screened during pregnancy, rapid HIV testing is recommended during the delivery admission.

Iron Deficiency Screening.

Iron deficiency is the second most common cause of anemia in pregnancy, affecting up to 50% of pregnant women worldwide.⁶⁵ Increased iron turnover, along with increased erythrocyte production and fetoplacental growth, can lead to worsening iron deficiency in pregnancy. Iron deficiency is characterized by a microcytic anemia, which can have serious consequences in pregnancy such as fetal growth restriction, premature birth, and low birth weight. Maternal iron deficiency reduces iron stores in the fetus.⁶⁶ Perinatal iron deficiency, particularly in the third trimester, has been shown to impact fetal neurogenesis, development, and myelination.⁶⁷

ACOG recommends screening all pregnant women for anemia during pregnancy, though the USPSTF states that the evidence is insufficient (I statement) to screen pregnant women who do not have symptoms of iron deficiency anemia.^{68,69} Ideally, iron deficiency should be identified and treated before the third trimester, which will allow for ample time to replete iron stores and decrease the risk of neonatal iron deficiency.

A complete blood count (CBC) is sent, which also includes the mean corpuscular volume (MCV). In patients with anemia (hemoglobin <11 g/dL or hematocrit <33%) and low MCV, iron studies should be sent to evaluate for iron deficiency. Typically, screening is performed in nonpregnant adults with serum ferritin levels (with <30 ng/mL confirming a diagnosis of iron deficiency). However, for pregnant women, those with chronic medical conditions or borderline ferritin levels, complete iron studies may be required. These additional tests include serum iron, total iron binding capacity (TIBC), and transferrin saturation. For patients with microcytic anemia without evidence of iron deficiency, hemoglobin electrophoresis should be sent to rule out sickle cell disease or thalassemia. ACOG recommends a CBC be sent from the initial prenatal visit. Repeat screening for anemia may be considered between 24 and 28 weeks, with further evaluation and treatment based on results and standardized guidelines.

Gestational Diabetes Screening.

GDM is abnormal glucose tolerance in the setting of pregnancy, which is mediated by diabetogenic hormones secreted by the placenta. GDM affects 6% to 7% of pregnancies in the United States, with rates increasing over time.⁷⁰ GDM is associated with maternal risks, including cesarean delivery, preeclampsia, postpartum hemorrhage, and higher-order perineal laceration.

Fetal and neonatal risks of GDM include excessive fetal growth, polyhydramnios, stillbirth, shoulder dystocia, birth injury, NICU admission, neonatal hypoglycemia, and neonatal hyperbilirubinemia. Due to the significant morbidity associated with impaired glucose tolerance in pregnancy and GDM, ACOG recommends diabetes screening for all pregnant women,⁷¹ as diagnosis and treatment have been shown to improve maternal and fetal outcomes.

The most common screening test performed in the United States is two-step screening. A 50-g oral glucose tolerance test (OGTT) is administered and venous glucose checked 1 hour after the glucose load, with screening thresholds of 130 to 140 mg/dL used at various institutions. Patients with a positive 50-g screen then undergo a 100-g, 3-hour diagnostic OGTT. Patients are diagnosed with gestational diabetes when two or more values are abnormal on the 3-hour OGTT. Screening for GDM is recommended between 24 and 28 weeks' gestation for all pregnant women. ACOG recommends early screening for women who are overweight/obese (BMI >25) with one or more additional risk factor, including high-risk ethnicity, gestational diabetes in a prior pregnancy, hypertension, hypercholesterolemia, or first-degree relatives with diabetes mellitus.⁷¹

Genetic Testing and Aneuploidy Screening

ACOG recommends offering aneuploidy screening and diagnostic testing (with chorionic villus sampling or amniocentesis) to all pregnant women, regardless of maternal age.^{10,11} If indicated, pursue additional tests related to the mother's risk factors, such as screening for Tay–Sachs disease or other genetic disorders.

Prenatal Supplementation

Multivitamin and Mineral Supplementation.

Daily prenatal vitamin and mineral supplements should include 600 IU of vitamin D and at least 1,000 mg of calcium.²⁹ If not present in the prenatal vitamins, recommend 150 to 290 µg of daily iodine in pregnant and breastfeeding women, as iodine deficiency is widespread.⁷² Women should

be advised that excess amounts of fat-soluble vitamins like vitamins A, D, E, and K can cause toxicity.

Folic Acid Supplementation.

Folate deficiency in pregnancy has a well-documented association with neural tube defects (NTDs), and multiple studies have shown that folic acid supplementation reduces the risk of recurrent NTDs.⁷³ Folate requirements increase from 50 to 400 µg daily in pregnancy.⁶⁸ Folic acid is obtained from dietary sources such as leafy greens, legumes, and meat consumption. Food fortification is an additional source in the United States, though the amount of folic acid supplemented may not be sufficient to prevent NTDs.⁷⁴

ACOG recommends that all women contemplating pregnancy take 400 µg of folic acid supplementation in addition to a folate-rich diet,⁷³ which is also supported by the USPSTF (grade A recommendation).⁷⁵ For those women with a high risk of NTD, such as those with a previously affected pregnancy, 4 mg (4,000 µg) of supplementation is recommended. Supplementation should be initiated 3 months prior to conception and continued through the first trimester.

Iron Supplementation.

Iron requirements increase dramatically during pregnancy, with increasing amounts of iron needed with advancing gestation to support maternal erythrocyte mass, fetal RBC production, and fetoplacental growth. Cumulatively, 500 mg of iron is required to support maternal RBC production, and an additional 300 to 350 mg is needed for fetoplacental growth. Although studies have not directly demonstrated a benefit to maternal and fetal/neonatal health,⁷⁶ there are documented risks of iron deficiency in pregnancy (see Iron Deficiency Screening, p. 1113).

The CDC recommends 30 mg/day of oral iron supplementation be started at the first prenatal visit, which is the dose typically available in iron-containing prenatal vitamins. Additionally, women should be encouraged to ingest iron-rich foods. Patients with anemia should increase oral iron supplementation doses to 60 to 120 mg/day. For patients with profound iron-deficiency anemia, lack of response to oral supplementation, or advanced gestational age, intravenous iron supplementation may be required.

Unintended Pregnancy

Almost half of U.S. pregnancies are unintended (2.8 million of the 6.1 million pregnancies).⁷⁷ If a woman did not want to become pregnant at the time the pregnancy occurred, but did want to become pregnant at some point in the future, the pregnancy is considered *mistimed* (27% of pregnancies). If a woman did not want to become pregnant then or at any time in the future, the pregnancy is considered *unwanted* (18% of pregnancies). Among pregnancies in adolescents ages 15 to 19 years and younger than age 15 years, the percentage of unintended pregnancy climbs to over 80% and 98%, respectively.

Although the CDC notes that adolescent and teen pregnancy rates have steadily declined in the United States, they are still substantially higher than in other industrialized nations,⁷⁸ and have striking racial/ethnic and geographic disparities. In 2015, non-Hispanic black, Hispanic, and American Indian/Alaska Native teen birth rates were still one and a half to two times higher than the rate for non-Hispanic white adolescents.

It is important to counsel girls and women about the timing of ovulation in the menstrual cycle and how to plan or prevent pregnancy. Be familiar with the numerous options for contraception and their effectiveness listed in [Box 26-8](#).⁷⁹

Failure rates are lowest for the subdermal implant, IUD, female sterilization, and vasectomy at less than 0.8% per year (<1 pregnancy/100 women/year) and highest for male and female condoms, withdrawal, sponge in parous women, fertility awareness methods, and spermicides at more than 18% per year (or ≥ 18 pregnancies/100 women/year). Failure rates for injectables, oral contraceptives, the patch, vaginal ring, and diaphragm range from 6% to 12% per year (or 6 to 12 pregnancies/100 women/year).

Box 26-8. Types of Contraception Methods⁷⁹

Methods	Types of Contraception
Natural	Fertility awareness/periodic abstinence, withdrawal, lactation
Barrier	Male condom, female condom, diaphragm, cervical cap, sponge

Implantable	Intrauterine devices (IUD), subdermal implant of levonorgestrel
Pharmacologic/hormonal	Spermicide, oral contraceptives (estrogen and progesterone; progestin only), estrogen/progesterone injectables and patch, hormonal vaginal contraceptive ring, emergency contraception
Surgery (permanent)	Tubal ligation; transcervical sterilization; vasectomy

Take the time to understand the patient or couple's concerns and preferences and respect these preferences whenever possible. **Continued use of a preferred method is superior to a more effective method that is abandoned.** For adolescents, a confidential setting eases discussion of topics that may seem private and difficult to explore.

Table 26-1. Anatomic and Physiologic Changes in Normal Pregnancy¹

Organ System	Organ Interest	of Change in Pregnancy	Normal Clinical Relevance
Vital signs	Heart rate Blood pressure Respiratory rate Oxygen saturation	↑ (Progresses throughout gestation) ↓ (Nadir in second trimester) ←→ ←→	
Skin	Skin	Increased cutaneous blood flow	Dissipation of excess heat due to increased metabolism
	Hair	Hyperpigmentation Spider angiomas and palmar erythema Scalp hair thickening Hirsutism	Unclear clinical significance, likely related to hyperestrogenemia Unclear clinical significance. Severe hirsutism with signs of virilization should be investigated.
Respiratory	Lungs	↑ Oxygen consumption	Shifts CO ₂ from fetus to

	Diaphragm	<p>20%</p> <p>↓ Arterial pCO₂</p> <p>↑ Ventilation</p> <p>↓ TLV, RV, FRC</p> <p>↑ TV, minute ventilation</p> <p>↓ Pulmonary vascular resistance</p> <p>↔ Lung compliance</p> <p>Diaphragm elevated 4 cm</p>	<p>maternal circulation</p> <p>ABG will demonstrate respiratory alkalosis</p> <p>Aids in CO₂ removal</p> <p>Diaphragmatic elevation and increased minute ventilation contribute to sensation of dyspnea in pregnancy</p>
Cardiovascular	Heart	<p>↑ Cardiac output up to 50%</p> <p>Heart displaced left and upward</p> <p>Exaggerated split S1</p> <p>Hyperdynamic function</p>	<p>Related to both increased pulse and stroke volume. Further augmented by almost 20% in multifetal gestations.</p> <p>Appearance of cardiomegaly on imaging</p> <p>Systolic murmurs are common, in up to 90% of pregnant patients</p>
	Peripheral vasculature	<p>↓ Systemic vascular resistance</p> <p>↓ BP (diastolic > systolic)</p> <p>↓ Venous flow in the lower extremities due to compression by the gravid uterus</p>	<p>↑ Venous pooling and postural hypotension.</p> <p>↑ Dependent edema and varicose veins</p> <p>Predisposes to thrombosis.</p>
Gastrointestinal	<p>Stomach</p> <p>Intestinal tracts, large and small</p> <p>Hepatobiliary tree</p>	<p>↓ Gastric emptying</p> <p>↓ Esophageal sphincter tone</p> <p>Displaced superiorly and laterally</p> <p>↓ Motility</p> <p>↔ Liver size</p> <p>↑ Hepatic blood flow</p> <p>↓ Serum albumin concentration</p> <p>↓ Gallbladder motility</p>	<p>Contributes to nausea, acid reflux</p> <p>Appendicitis may present atypically.</p> <p>Contributes to hemorrhoids, constipation</p>

			↑ biliary stasis and incidence of cholesterol gallstones, cholecystitis ↑ risk of cholestasis
Hematologic	Plasma	↑ Circulating volume 40–45%	Provision of nutrients to the fetus/placenta, protection against impaired venous return
	Blood	↑ Erythrocyte production and volume ↑ Reticulocyte count ↑ Iron turnover ↓ Hemoglobin and hematocrit ↑ Leukocytosis ↓ Platelets ↑ Inflammatory markers (CRP, ESR)	
			Protection against blood loss during parturition Unclear clinical significance—related to hemodilution and ↑ consumption Leads to iron deficiency anemia, pica Increased risk of epistaxis, nasal congestion Unreliable markers of inflammation
	Coagulation	↑ Clotting factors (except factors XI and XIII) ↑ Fibrinogen ↓ Protein C and total protein S ↑ Fibrinolysis and ↑ D-dimer	Maintains balance of coagulation and fibrinolysis—overall hypercoagulable state D-dimer is an unreliable marker of thrombotic risk
Urinary	Bladder	Hyperplasia of bladder muscle and connective tissue	↑ urinary frequency and incontinence
	Ureters	Elevation of trigone ↑ Bladder pressure	Contributes to hydronephrosis, more commonly right-sided
	Kidneys	Laterally displaced and compressed ↑ Dilation and relaxation	

		↑ Renin–angiotensin–aldosterone system ↑ Kidney size ↑ GFR and plasma flow ↓ Serum creatinine ↑ Creatinine clearance 30%	Maintains BP in the first trimester. Hypertension does not result in normal pregnancy due to angiotensin II refractoriness as pregnancy progresses. Contributes to urinary frequency Cr >0.9 mg/dL should be evaluated
Musculoskeletal	Spine	Lumbar lordosis Pelvic joint relaxation—symphysis pubis, sacroiliac and sacrococcygeal joints	Shifts center of gravity to accommodate the gravid uterus. May contribute to low back pain. Pubic symphysis separation >1 cm may cause significant pain and gait disturbance

CRP, c-reactive protein; ESR, erythrocyte sedimentation rate; VTE, venous thromboembolism; LV, left ventricle; BP, blood pressure; TLV, total lung volume; RV, residual volume; FRC, functional residual capacity; TV, tidal volume; CO₂, carbon dioxide; GFR, glomerular filtration rate.

REFERENCES

1. Cunningham FG, Leveno KL, Bloom SL, et al., eds. Chapter 2: Maternal anatomy, [Chapter 4: Maternal physiology](#). In: *Williams Obstetrics*. 25th ed. New York: McGraw-Hill, Medical Publishers Division; 2018.
2. American College of Obstetricians and Gynecologists. ACOG Practice Bulletin No. 196 Summary: Thromboembolism in Pregnancy. *Obstet Gynecol*. 2018;132(1):243–248.
3. McCormack MC, Wise RA. Respiratory physiology in pregnancy. *Respir Med*. 2009;1:1. Available at <http://www.libreriauniverso.it/pdf/9781934115121.pdf>. Accessed November 9, 2018.
4. Nwabuobi C, Arlier S, Schatz F, et al. hCG: biological functions and clinical applications. *Int J Mol Sci*. 2017;18:E2037.
5. Noctor E, Dunne FP. Type 2 diabetes after gestational diabetes: The influence of changing diagnostic criteria. *World J Diabetes*. 2015;6:234–244.
6. Kim C, Newton KM, Knopp RH. Gestational diabetes and the incidence of type II diabetes: a systematic review. *Diabetes Care*. 2002;25:1862–1888.

7. American Diabetes Association. 13. Management of diabetes in pregnancy: standards of medical care in diabetes—2018. *Diabetes Care*. 2018;41(Suppl 1):S137–S143.
8. Patton PE, Samuels MH, Trinidad R, et al. Controversies in the management of hypothyroidism during pregnancy. *Obstet Gynecol Surv*. 2014;69:346–358.
9. American College of Obstetricians and Gynecologists. ACOG Practice Bulletin No. 189. Nausea and vomiting of pregnancy. *Obstet Gynecol*. 2018;131:e15–e30.
10. Creinin MD, Simhan HN. Can we communicate gravidity and parity better? *Obstet Gynecol*. 2009;113(3):709–711.
11. American College of Obstetricians and Gynecologists. Practice bulletin No. 162: prenatal diagnostic testing for genetic disorders. *Obstet Gynecol*. 2016;127:e108–e122.
12. American College of Obstetricians and Gynecologists. Practice Bulletin No. 163: Screening for Fetal Aneuploidy. *Obstet Gynecol*. 2016;127:e123–e137.
13. American College of Obstetricians and Gynecologists. Frequently asked questions—FAQ179. Carrier screening, April 2017. Available at <https://www.acog.org/Patients/FAQs/Carrier-Screening>. Accessed November 9, 2018.
14. Lord SJ, Bernstein L, Johnson KA, et al. Breast cancer risk and hormone receptor status in older women by parity, age of first birth, and breastfeeding: a case-control study. *Cancer Epidemiol Biomarkers Prev*. 2008;17:1723–1730.
15. Ursin G, Bernstein L, Lord SJ, et al. Reproductive factors and subtypes of breast cancer defined by hormone receptor and histology. *Br J Cancer*. 2005;93:364–371.
16. U.S. Preventive Services Task Force. Final Recommendation Statement: Breastfeeding: Primary Care Interventions. October 2016. Available at <https://www.uspreventiveservicestaskforce.org/Page/Document/RecommendationStatementFinal/breastfeeding-primary-care-interventions>. Accessed November 9, 2018.
17. DeFranco EA, Ehrlich S, Muglia LJ. Influence of interpregnancy interval on birth timing. *BJOG*. 2014;121;1633–1640.
18. Thiel de Bocanegra H, Chang R, Howell M, et al. Interpregnancy intervals: impact of postpartum contraceptive effectiveness and coverage. *Am J Obstet Gynecol*. 2014;210;311.e1–311.e8.
19. American College of Obstetricians and Gynecologists, American Academy of Pediatrics. *Guidelines for Perinatal Care*. 8th ed. Available at <http://www.acog.org/About-ACOG/ACOG-Departments/Breastfeeding/ACOG-Clinical-Guidelines>. Accessed November 9, 2018.
20. American College of Obstetricians and Gynecologists; Task Force on Hypertension in Pregnancy. Hypertension in pregnancy. Report of the American College of Obstetricians and Gynecologists' Task Force on Hypertension in Pregnancy. *Obstet Gynecol*. 2013;122:1122–1131.
21. Cunningham FG, Leveno KL, Bloom SL, et al., eds. Chapter 40: Hypertensive disorders, Chapter 50: Chronic hypertension. In: *Williams Obstetrics*. 25th ed. New York: McGraw-Hill, Medical Publishers Division; 2018.
22. Pay AS, Wiik J, Backe B, et al. Symphysis-fundus height measurement to predict small-for-gestational-age status at birth: a systematic review. *BMC Pregnancy Childbirth*. 2015;15:22.
23. White LJ, Lee SJ, Stepniowska K, et al. Estimation of gestational age from fundal height: a solution for resource-poor settings. *J R Soc Interface*. 2012;9:503–510.

24. Robert Peter J, Ho JJ, Valliapan J, et al. Symphysial fundal height (SFH) measurement in pregnancy for detecting abnormal fetal growth. *Cochrane Database Syst Rev*. 2015;(9):CD008136.
25. Powe CE, Levine RJ, Karumanchi SA. Preeclampsia, a disease of the maternal endothelium: the role of antiangiogenic factors and implications for later cardiovascular disease. *Circulation*. 2011;123:2856–2869.
26. Chen CW, Jaffe IZ, Karumanchi SA. Pre-eclampsia and cardiovascular disease. *Cardiovasc Res*. 2014;101:579–586.
27. Kirkham C, Harris S, Grzybowski S. Evidence-based prenatal care: part I. General prenatal care and counseling issues. *Am Fam Physician*. 2005;71:1307–1316.
28. Goetzinger KR, Odibo AO, Shanks AL, et al. Clinical accuracy of estimated fetal weight in term pregnancies in a teaching hospital. *J Matern Fetal Neonatal Med*. 2014;27:89–93.
29. American College of Obstetricians and Gynecologists. Frequently asked questions—FAQ001. Nutrition during pregnancy. February 2018. Available at <http://www.acog.org/Patients/FAQs/Nutrition-During-Pregnancy>. Accessed November 9, 2018.
30. American College of Obstetricians and Gynecologists. ACOG Practice Advisory: Update on seafood consumption during pregnancy. 2017. Available at <http://www.acog.org/About-ACOG/News-Room/Practice-Advisories/ACOG-Practice-Advisory-Seafood-Consumption-During-Pregnancy>. Accessed November 9, 2018.
31. U.S. Food and Drug Administration. Eating fish: what pregnant women and parents should know. Updated November 29, 2017. Available at <https://www.fda.gov/Food/ResourcesForYou/Consumers/ucm393070.htm>. Accessed November 9, 2018.
32. U.S. Department of Agriculture. Pregnancy Weight Gain Calculator. [ChooseMyPlate.gov](http://www.choosemyplate.gov/pregnancy-weight-gain-calculator). Available at <http://www.choosemyplate.gov/pregnancy-weight-gain-calculator>. Accessed November 9, 2018.
33. American College of Obstetricians and Gynecologists. ACOG Committee Opinion No. 548. Weight gain during pregnancy. *Obstet Gynecol*. 2013;121:210–212.
34. Rasmussen KM, Yaktine AL, eds., and Institute of Medicine. *Committee to Reexamine IOM Pregnancy Weight Guidelines. Weight Gain During Pregnancy: Re-Examining The Guidelines*. Washington, DC: National Academies Press; 2009. Available at <http://www.ncbi.nlm.nih.gov/books/NBK32813/>. Accessed April 30, 2018.
35. Evenson KR, Barakat R, Brown WJ, et al. Guidelines for physical activity during pregnancy: comparisons from around the world. *Am J Lifestyle Med*. 2014;8:102–121.
36. Evenson KR, Wen F. National trends in self-reported physical activity and sedentary behaviors among pregnant women: NHANES 1999–2006. *Prev Med*. 2010;50:123–128.
37. American College of Obstetricians and Gynecologists. ACOG Committee Opinion No. 650: Physical Activity and Exercise During Pregnancy and the Postpartum Period. *Obstet Gynecol*. 2015;126:e135–e142.
38. Cunningham FG, Leveno KL, Bloom SL, et al., eds. Chapter 9: Prenatal care. In: *Williams Obstetrics*. 25th ed. New York: McGraw-Hill, Medical Publishers Division; 2018.
39. American College of Obstetricians and Gynecologists. Smoking cessation during pregnancy. Committee Opinion No. 721. *Obstet Gynecol*. 2017;130:e200–e204.

40. American College of Obstetricians and Gynecologists. Committee opinion no. 496: At-risk drinking and alcohol dependence: obstetric and gynecologic implications. *Obstet Gynecol.* 2011;118:383–388.
41. Centers for Disease Control and Prevention. Alcohol Use in Pregnancy. Available at https://www.cdc.gov/ncbddd/fasd/documents/fasd_alcoholuse.pdf. Accessed November 18, 2018.
42. Centers for Disease Control and Prevention. Guidelines For The Identification And Management Of Lead Exposure In Pregnant And Lactating Women. Available at: <https://www.cdc.gov/nceh/lead/publications/leadandpregnancy2010.pdf>. Accessed November 18, 2019.
43. US Preventive Services Task Force, Curry SJ, Krist AH. Interventions to prevent perinatal depression: US Preventive Services Task Force recommendation statement. *JAMA.* 2019;321(6):580–587.
44. Centers for Disease Control and Prevention. Prevalence of Selected Maternal and Child Health Indicators* for all PRAMS sites, Pregnancy Risk Assessment Monitoring System (PRAMS), 2012–2015. Available at <https://www.cdc.gov/prams/prams-data/mch-indicators.html>. Accessed November 18, 2018.
45. American College of Obstetricians and Gynecologists. ACOG Committee Opinion No. 757. Screening for perinatal depression. *Obstet Gynecol.* 2018;132:e208–e212.
46. Cox JL, Holden JM, Sagovsky R. Detection of postnatal depression. Development of the 10-item Edinburgh Postnatal Depression Scale. *Br J Psychiatry.* 1987;150:782–786.
47. O'Connor E, Rossom RC, Henninger M, et al. *Screening for Depression in Adults: An Updated Systematic Evidence Review for the U.S. Preventive Services Task Force. Evidence Synthesis No. 128. AHRQ Publication No. 14-05208-EF-1.* Rockville, MD: Agency for Healthcare Research and Quality; 2016.
48. Kroenke K, Spitzer RL, Williams JB. The PHQ-9: validity of a brief depression severity measure. *J Gen Intern Med.* 2001;16:606–613.
49. U.S. Preventive Services Task Force. Final Recommendation Statement: Depression in Adults: Screening. January 2016. Available at <https://www.uspreventiveservicestaskforce.org/Page/Document/RecommendationStatementFinal/depression-in-adults-screening1#citation32>. Accessed November 5, 2018.
50. American College of Obstetricians and Gynecologists. Committee opinion No. 718: update on immunization and pregnancy: tetanus, diphtheria, and pertussis vaccination. *Obstet Gynecol.* 2017;130:e153–e157.
51. American College of Obstetricians and Gynecologists. ACOG Committee Opinion No. 732: Influenza Vaccination During Pregnancy. *Obstet Gynecol.* 2018;131:e109–e114.
52. Centers for Disease Control and Prevention. Maternal Vaccination. September 2016. Available at <https://www.cdc.gov/vaccines/pregnancy/downloads/immunizations-preg-chart.pdf>. Accessed April 30, 2018.
53. American College of Obstetricians and Gynecologists. ACOG Practice Bulletin No. 192. Management of alloimmunization during pregnancy. *Obstet Gynecol.* 2018;131:e82–e90.
54. American College of Obstetricians and Gynecologists. Practice Bulletin No. 181. Prevention of Rh D alloimmunization. *Obstet Gynecol.* 2017;130:e57–e70.
55. American Academy of Pediatrics and the American College of Obstetricians and Gynecologists. Guidelines for Perinatal Care, Eighth Edition. September 2017. Guidelines on antenatal care.

Available at <https://www.acog.org/Clinical-Guidance-and-Publications/Guidelines-for-Perinatal-Care>. Accessed November 5, 2018.

56. Centers for Disease Control and Prevention. Sexually Transmitted Disease Surveillance 2017. STDs in Women and Infants. Updated July 24, 2018. Available at <https://www.cdc.gov/std/stats17/womenandinf.htm>. Accessed November 6, 2018.
57. Walker DG, Walker GJ. Prevention of congenital syphilis— time for action. *Bull World Health Organ*. 2004;82:401.
58. Clinical Practice: Syphilis Resurgence Reminds Us of the Importance of STD Screening and Treatment during Prenatal Care. Available at <https://www.acog.org/About-ACOG/ACOG-Departments/ACOG-Rounds/May-2017/Syphilis-Resurgence>. Accessed November 18, 2018.
59. Centers for Disease Control and Prevention. Syphilis During Pregnancy. Available at <https://www.cdc.gov/std/tg2015/syphilis-pregnancy.htm>. Accessed November 6, 2018.
60. Nicolle LE, Bradley S, Colgan R, et al. Infectious Diseases Society of America guidelines for the diagnosis and treatment of asymptomatic bacteriuria in adults. *Clin Infect Dis*. 2005;40:643–654.
61. Terrault NA, Lok ASF, McMahon BJ, et al. Update on prevention, diagnosis, and treatment of chronic hepatitis B: AASLD 2018 hepatitis B guidance. *Hepatology*. 2018;67:1560–1599.
62. Stevens CE, Beasley RP, Tsui J, et al. Vertical transmission of hepatitis B antigen in Taiwan. *N Engl J Med*. 1975;292:771–774.
63. Panel on Treatment of Pregnant Women with HIV Infection and Prevention of Perinatal Transmission. Recommendations for Use of Antiretroviral Drugs in Transmission in the United States. Available at <http://aidsinfo.nih.gov/contentfiles/lvguidelines/PerinatalGL.pdf>. Accessed November 6, 2018.
64. Centers for Disease Control and Prevention (CDC). Laboratory Testing for the Diagnosis of HIV Infection: Updated Recommendations. <https://www.cdc.gov/mmwr/preview/mmwrhtml/rr5514a1.htm>. Accessed November 6, 2018.
65. McLean E, Cogswell M, Egli I, et al. Worldwide prevalence of anaemia, WHO vitamin and mineral nutrition information system, 1993–2005. *Public Health Nutr*. 2009;12:444–454.
66. Rao R, Georgieff MK. Iron in fetal and neonatal nutrition. *Semin Fetal Neonatal Med*. 2007;12:54–63.
67. Radlowski EC, Johnson RW. Perinatal iron deficiency and neurocognitive development. *Front Hum Neurosci*. 2013;7:585.
68. American College of Obstetricians and Gynecologists. ACOG Practice Bulletin No. 95. Anemia in pregnancy. *Obstet Gynecol*. 2008;112:201–207.
69. Siu AL, U.S. Preventive Services Task Force. Screening for iron deficiency anemia and iron supplementation in pregnant women to improve maternal health and birth outcomes: U.S. Preventive Services Task Force recommendation statement. *Ann Intern Med*. 2015;163:529–536.
70. Ferrara A. Increasing prevalence of gestational diabetes mellitus: a public health perspective. *Diabetes Care*. 2007;30 Suppl 2:S141–S146.
71. American College of Obstetricians and Gynecologists. ACOG Practice Bulletin No. 190: Gestational Diabetes Mellitus. *Obstet Gynecol*. 2018;131:e49–e64.
72. American Academy of Pediatrics. Pregnant and breastfeeding women may be deficient in iodine; AAP recommends supplements. May 26, 2014. Available at <https://www.aap.org/en-us/about-the->

[aap/aap-press-room/Pages/Pregnant-and-Breastfeeding-Women-May-Be-.aspx](#). Accessed November 9, 2018.

73. American College of Obstetricians and Gynecologists. ACOG Practice Bulletin No. 187. Neural tube defects. *Obstet Gynecol*. 2017;130:e279–e290.
74. Tinker SC, Cogswell ME, Devine O, et al. Folic acid intake among U.S. women aged 15–44 years, National Health and Nutrition Examination Survey, 2003–2006. *Am J Prev Med*. 2010;38:534–542.
75. Bibbins-Domingo K, Grossman DC, et al. Folic Acid supplementation for the prevention of neural tube defects: US Preventive Services Task Force recommendation statement. *JAMA*. 2017;317:183–189.
76. Peña-Rosas JP, De-Regil LM, Garcia-Casal MN, et al. Daily oral iron supplementation during pregnancy. *Cochrane Database Syst Rev*. 2015;(7):CD004736.
77. Guttmacher Institute. Unintended Pregnancy in the United States. Available at <https://www.guttmacher.org/fact-sheet/unintended-pregnancy-united-states>. Accessed November 18, 2018.
78. Centers for Disease Control and Prevention. Reproductive health. Teen pregnancy—About teen pregnancy. Updated May 19, 2015. Available at <http://www.cdc.gov/teenpregnancy/about/index.htm>. See also Unintended pregnancy prevention. Available at <http://www.cdc.gov/reproductivehealth/UnintendedPregnancy/index.htm>. Accessed November 8, 2018.
79. Centers for Disease Control and Prevention. Reproductive health. Contraception. Updated April 22, 2015. Available at <http://www.cdc.gov/reproductivehealth/UnintendedPregnancy/Contraception.htm>. Accessed November 8, 2018.

CHAPTER 27

Older Adult

The Bates' suite offers these additional resources to enhance learning and facilitate understanding of this chapter:

- *Bates' Pocket Guide to Physical Examination and History Taking*, 9th edition
- *Bates' Visual Guide to Physical Examination (Vol. 4: Head-to-Toe Assessment: Older Adult)*
- thePoint online resources, for students and instructors:
<http://thepoint.lww.com>

The World Health Organization has recognized the aging of the population in many countries around the world as one of the most significant challenges of the 21st century. It has been estimated that by the year 2050, the number of people older than 60 years worldwide will exceed 2 billion.¹ Older Americans now number more than 46 million people and are expected to reach 98 million by 2060, nearly 24% of the total population. In fact, the fastest growing age group in the United States is the oldest-old (>85 years), a group projected to reach 20 million in 2060.^{2,3} In the United States, life span at birth is currently 81 years for women and 76 years for men.^{1,2} In several countries in Asia and Europe, the average life expectancy has already exceeded 80 years, particularly among women. Hence, the “demographic imperative” to societies worldwide is to maximize not only life span but also “health span,” so that older adults maintain full function as long as possible, enjoying rich and active lives in their homes and communities (Fig. 27-1).



Figure 27-1. Older adults maximizing health span can enjoy rich, active lives. (Used with permission from Shutterstock. By WitthayaP.)

Although statistics group aging by decades, aging is hardly chronologic, measured by time in years, but encompasses the complex interplay of health and illness. Studies show that *healthy* or “*successful*” aging is not strictly clinical but rests on variables such as positive cognition and mental health, physical activity, and social networks.⁴ Promoting healthy aging thus leads to interactive goals in clinical care—“an informed activated patient interacting with a prepared proactive team, resulting in high-quality satisfying encounters and improved outcomes” and a distinct set of clinical attitudes and skills.^{5–7} This approach individualizes decision making and allows patients to express preferences about which “health states are important to them and their relative priority” (Box 27-1).^{8,9}

This chapter uses the term “older adult” for persons 65 years and older over terms such as “senior,” “aged,” or “elderly.”¹⁰ Society’s preferences for words and terms change too often, too fast, and too arbitrarily to make definitive recommendations about usage.¹¹ Take the time to find out which term your older adult patients prefer.

Box 27-1. Key Points in the Care of the Older Adult in the Primary Care Setting¹²

- It is crucial to recognize geriatric syndromes, multifactorial conditions occurring primarily in older adults, in the primary care setting.

- The most important geriatric syndromes in primary care are falls, urinary incontinence, frailty, and cognitive impairment.
- Elements of ideal geriatric primary care include assessment of functional status, frequent medication review, careful evaluation of the benefits and burdens of any new test or treatment, and frequent assessment of goals of care and prognosis.
- Innovative delivery systems—either comprehensive care, consulting assessment or hospital-level care for acute conditions at home—can improve geriatric primary care. High-value features of geriatric care systems include ensuring 24/7 access to care, providing a team-based approach in performing medication reconciliation and comprehensive geriatric assessments, and integrating palliative care into treatment planning.

ANATOMY AND PHYSIOLOGY

Primary aging reflects changes in physiologic reserves over time that are independent of changes from disease. However, these changes can lead to the development of multiple impairments, decline in overall functional capacity, and associated morbidity and mortality.¹³ These significant alterations in physiology tend to have the most impact during periods of stress, such as exposure to fluctuating temperatures, dehydration, or even shock. For example, decreased cutaneous vasoconstriction and sweat production can impair responses to heat; declines in thirst may delay recovery from dehydration; and the physiologic drops in maximum cardiac output, left ventricular filling, and maximum heart rate may impair the response to shock.

See [Table 27-1, Age-Associated Changes with Aging](#), pp. 1163–1166.

Vital Signs

Blood Pressure.

Systolic blood pressure (SBP) tends to rise with aging especially in Europe, as well as many countries with substantial European ancestral populations in the Americas.¹⁴ The aorta and large arteries stiffen and become atherosclerotic. As the aorta becomes less distensible, a given stroke volume causes a greater rise in SBP. Diastolic blood pressure (DBP) stops rising at approximately the sixth decade.

With the greater rise in SBP, systolic hypertension with a widened pulse pressure (PP) often ensues.

At the other extreme, many older adults develop *orthostatic (postural) hypotension*—a sudden drop in blood pressure when rising to a standing position.

See Chapter 16, Cardiovascular System, Table 16-3, Syncope and Similar Disorders, pp. 542–545.

Heart Rate and Rhythm.

In older adults, resting heart rate remains unchanged, but there are declines in the pacemaker cells of the sinoatrial node and the maximal heart rate, which affect the response to exercise and physiologic stress.¹⁵ Older adults are more likely to have abnormal heart rhythms such as atrial or ventricular ectopy.

Asymptomatic rhythm changes are generally benign. However, some rhythm changes cause *syncope*, which is a temporary loss of consciousness.

Respiratory Rate and Temperature.

Respiratory rate and temperature are unchanged, but changes in temperature regulation lead to a susceptibility to hypothermia.

Skin, Nails, and Hair

With age, the skin wrinkles, becomes lax, and loses turgor. The dermis is less vascular, causing lighter skin to look paler and opaquer. Skin on the backs of the hands and forearms appears thin, fragile, loose, and transparent. There may be purple patches or macules, termed **actinic purpura**, that fade over time. These spots and patches come from blood that has leaked through poorly supported capillaries and spread within the dermis (Fig. 27-2).

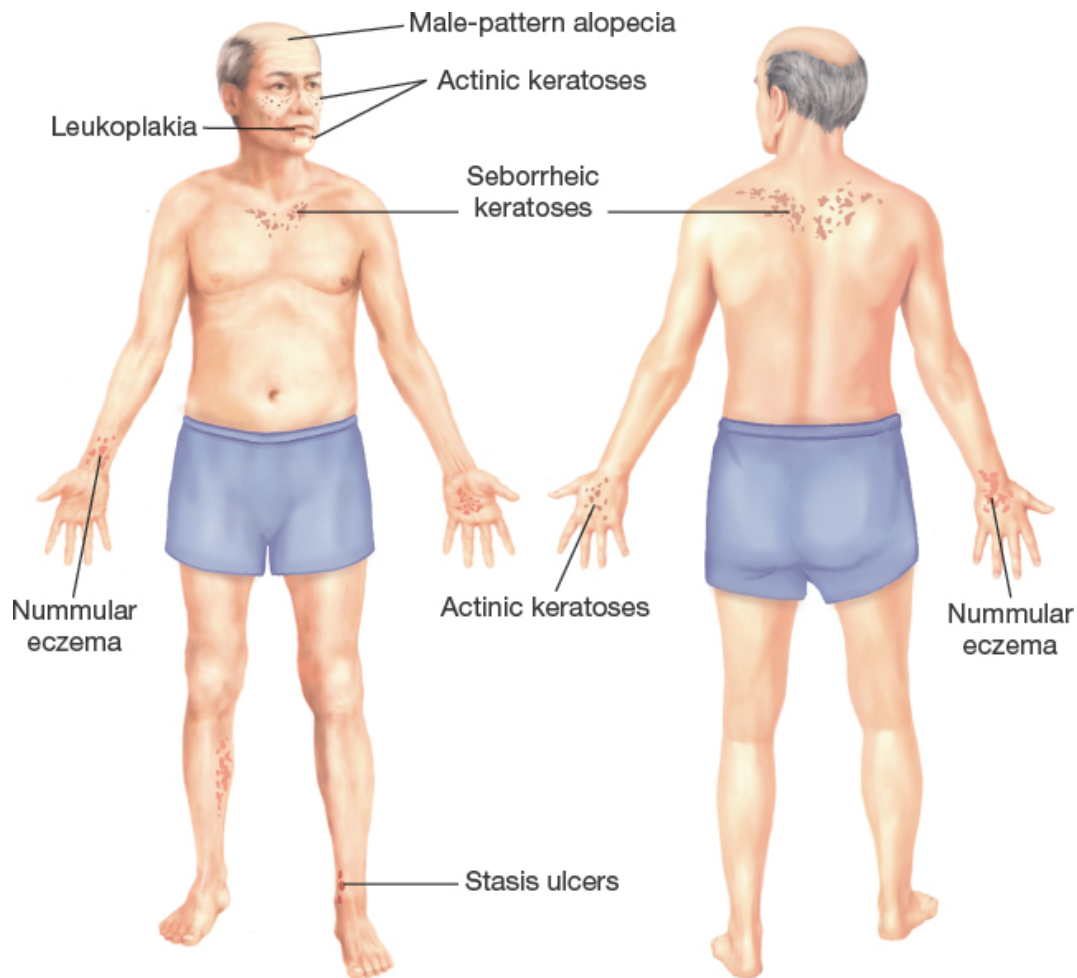

FIGURE 27-2. Skin and hair changes in older adults.

Nails lose luster with age and may yellow and thicken, especially on the toes. Hair undergoes a series of changes. Scalp hair loses its pigment, changing hair color to gray. Hair loss on the scalp is genetically determined. As early as 20 years, a man's hairline may start to recede at the temples and then at the vertex. In women, hair loss follows a similar but less severe pattern. In both sexes, the number of scalp hairs decreases in a generalized pattern, and the diameter of each hair gets smaller. There is also normal hair loss elsewhere on the body—the trunk, pubic areas, axillae, and limbs. Women over 55 years may develop coarse facial hairs on the chin and upper lip.

See Chapter 10, Skin, Hair, and Nails, Table 10-4, Rough Lesions: Actinic Keratoses, Squamous Cell Carcinoma, and Their Mimics, p. 313, and Table 10-8, Hair Loss, pp. 322–324.

Many of these changes are more common in lighter-skinned patients and may not apply to patients with darker skin tones. For example, Native American men have relatively little facial and body hair compared with lighter-skinned men and should be evaluated according to their own norms.

Eyes

The eyes, ears, and mouth show more visible changes of aging. The fat that surrounds and cushions the eyes within the bony orbit may atrophy, making the eyeballs appear to recede. The skin of the eyelids becomes wrinkled and may hang in looser folds. Fat may push the fascia of the eyelids forward, creating soft bulges, especially in the lower lids and the inner third of the upper lids. Because of fewer lacrimal secretions, older patients may complain of dry eyes. The corneas lose some of their luster.

The pupils become smaller, making it more difficult to examine the ocular fundi. The pupils may also become slightly irregular but should continue to respond to light and show the near reaction (see [Fig. 12-18](#), p. 370).

Visual acuity remains fairly constant between ages 20 and 50 years. It diminishes gradually until approximately 70 years and then more rapidly. Nevertheless, most older adults retain good to adequate vision (20/20 to 20/70 as measured by standard charts). [Near vision, however, begins to blur noticeably for virtually everyone.](#) From childhood on, the lens gradually loses its elasticity, with progressive loss of accommodation and the ability to focus on nearby objects. Ensuing **presbyopia** usually becomes noticeable during the fifth decade ([Fig. 27-3](#)). Thickening and yellowing of the lens impairs the passage of light to the retina, requiring more light for reading and doing fine work.

Aging increases the risk of developing cataracts, glaucoma, and macular degeneration.

Cataracts affect 10% of patients in their 60s and over 30% in their 80s.

Because the lens continues to expand with aging, it may push the iris forward, narrowing the angle between iris and cornea and increasing the risk of narrow-angle glaucoma.

See Chapter 12, Eyes, Table 12-3, Variations and Abnormalities of the Eyelids, p. 385, and Table 12-5, Opacities of the Cornea and Lens, p. 387.

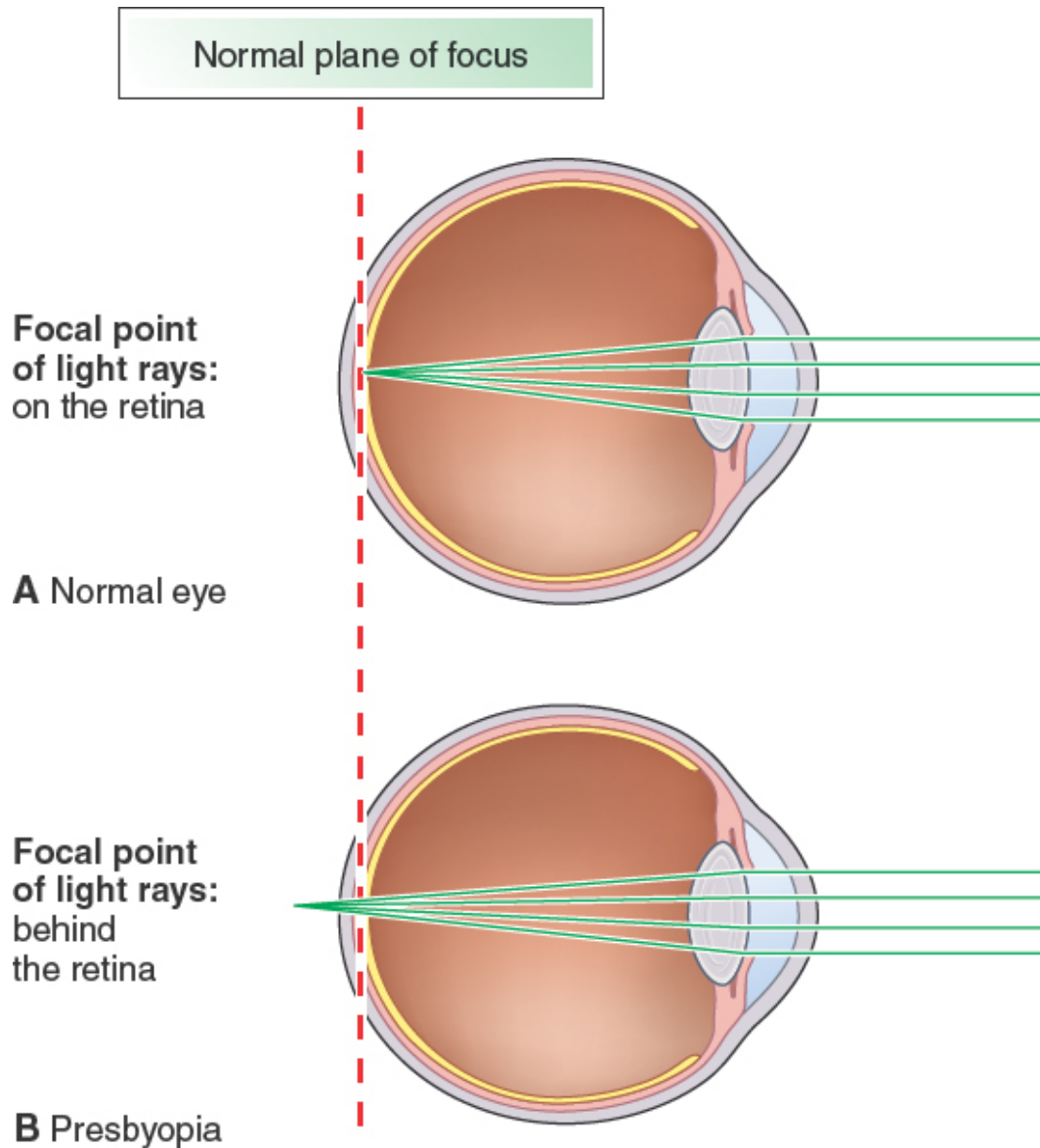

FIGURE 27-3. Refractive changes with aging. **A.** Normal. **B.** Presbyopia. With age, the lens stiffens and can no longer cause rays from near objects to converge on the retina.

Rays converge behind the retina. (From McConnell TH. *The Nature of Disease: Pathology for the Health Professions*. 2nd ed. Jones & Bartlett Learning; 2014, Fig. 25-5.)

Ears

Hearing acuity usually declines with age. Early losses, which start in young adulthood, involve primarily the high-pitched sounds beyond the range of human speech and have relatively little functional significance. Gradually, loss extends to sounds in the middle and lower ranges. Hearing loss associated with aging, known as **presbycusis**, becomes increasingly evident, usually after age 50 years.

Nose, Mouth, Teeth, and Lymph Nodes

With aging, there are decreased salivary secretions and loss of taste; medications and various diseases can exacerbate these changes. Decreased olfaction and increased sensitivity to bitterness and saltiness also affect taste. Teeth may wear down, become abraded, or fall out due to dental caries or periodontal disease. In patients without teeth, the lower portion of the face looks small and sunken, with accentuated “purse-string” wrinkles radiating from the mouth. The bony ridges of the jaws that once surrounded the tooth sockets are gradually resorbed, especially in the lower jaw. With aging, the cervical lymph nodes become less palpable. In contrast, the submandibular glands become easier to feel.

Overclosure of the mouth may lead to maceration of the skin at the corners, or *angular cheilitis*.

See Chapter 14, Throat and Oral Cavity, pp. 419–421.

Thorax and Lungs

As people age, they lose lung capacity during exercise.¹⁶ The chest wall becomes stiffer and harder to move, respiratory muscles may weaken, and the lungs lose some of their elastic recoil. Lung mass and the surface area for gas exchange decline, and residual volume increases as the alveoli enlarge. An increase in closing volumes of small airways predisposes to atelectasis and risk of pneumonia. Diaphragmatic strength declines. The speed of breathing out with maximal effort gradually diminishes, and coughing becomes less effective. There is a decrease in arterial pO_2 , but the O_2 saturation normally remains above 90%.

Skeletal changes can accentuate the dorsal curve of the thoracic spine.

Osteoporotic vertebral collapse produces *kyphosis*, which increases the anteroposterior diameter of the chest. However, the resulting “barrel chest” has little effect on function.

Cardiovascular System

A number of changes occur in the neck vessels, cardiac output, heart sounds, and murmurs.

Review the effects of aging on blood pressure and heart rate described on p. 1154.

Neck Vessels.

Lengthening and tortuosity of the aorta and its branches occasionally result in kinking or buckling of the carotid artery low in the neck, especially on the right. The resulting pulsatile mass, occurring chiefly in women with hypertension, may be mistaken for a carotid aneurysm—a true dilatation of the artery. A tortuous aorta occasionally raises the pressure in the jugular veins on the left side of the neck by impairing their drainage within the thorax.

In older adults, systolic bruits heard in the middle or upper portions of the carotid arteries indicate stenosis from atherosclerotic plaque. Cervical bruits in younger people are usually innocent.

See discussion of carotid bruits in [Chapter 16, Cardiovascular System](#), p. 1148.

Cardiac Output.

Myocardial contraction is less responsive to stimulation from β -adrenergic catecholamines. There is a modest drop in resting heart rate, but a significant drop in the maximum heart rate during exercise. Although heart rate drops, stroke volume increases, so cardiac output is maintained. Diastolic dysfunction arises from decreased early diastolic filling and greater dependence on atrial contraction. There is increased myocardial stiffness, notably in the left ventricle, which also hypertrophies.

Risk of heart failure increases with loss of atrial contraction and onset of atrial fibrillation due to decreased ventricular filling.

Extra Heart Sounds—S₃ and S₄.

As a person ages, decreased ventricular compliance and impaired ventricular filling result in a *fourth heart sound*, often auscultated in otherwise healthy older people. In contrast, auscultating a *third heart sound*, is strongly suggestive of heart failure from volume overload of the left ventricle in conditions like heart failure and valvular heart disease (e.g., mitral regurgitation).

An S₄ is seldom heard in young adults other than well-conditioned athletes.

A physiologic S₃ is commonly heard in children and may persist as late as age 40 years, especially in women.

See Chapter 16, Cardiovascular System, Table 16-9, Extra Heart Sounds in Diastole, p. 551.

Cardiac Murmurs.

Middle-aged and older adults commonly have a *systolic aortic murmur*. This murmur is detected in approximately one-third of people at age 60 years, and in more than half of those reaching 85 years.¹⁷ With aging, fibrotic changes thicken the bases of the aortic cusps. Calcification follows, resulting in audible vibrations. Turbulence produced by blood flow into a dilated aorta may further augment this murmur. In most older adults, the process of fibrosis and calcification, known as *aortic sclerosis*, does not impede blood flow.

The aortic valve leaflets can become calcified and immobile, resulting in *aortic stenosis* and outflow obstruction. Clinically distinguishing aortic sclerosis from aortic stenosis is difficult. Both carry increased risk for cardiovascular morbidity and mortality.¹⁷

See Chapter 16, Cardiovascular System, Table 16-10, Midsystolic Murmurs, pp. 552–553.

Similar changes alter the mitral valve, but usually about one decade later than the aortic valve. Calcification of the mitral valve annulus, or valve ring, impedes normal valve closure during systole, causing the systolic murmur of *mitral regurgitation*.

This change in the configuration of the mitral valve may become pathologic as volume overload increases in the left ventricle.

Peripheral Vascular System

The peripheral arteries tend to lengthen, become tortuous, and feel harder and less resilient. There is increased arterial stiffness and decreased endothelial function.¹⁶

Although arterial and venous disorders, especially atherosclerosis, are more common in older adults, these are not normal changes of aging. Loss of arterial pulsations is not typical and demands careful evaluation.

Abdominal or back pain in older adults raises the important concern of possible abdominal aortic aneurysm, especially in male smokers over age 65 years.

Rarely, after age 50 years but especially after age 70 years, the temporal arteries may develop giant cell, or temporal, arteritis, leading to loss of vision in 15% of patients and headache and jaw claudication.

Breasts and Axillae

The normal adult female breast is soft but may be granular, nodular, or lumpy. This uneven texture represents physiologic nodularity, palpable throughout or only in parts of the breasts. With aging, the female breasts tend to get smaller, more flaccid, and more pendulous as glandular tissue atrophies and is replaced by fat. The ducts surrounding the nipple may become more palpable as firm stringy strands. Axillary hair diminishes. Males may develop gynecomastia or increased breast fullness due to obesity and hormonal changes.

Abdomen

During the middle and later years, the abdominal muscles tend to weaken, there is decreased activity of lipoprotein lipase, and fat may accumulate in the lower abdomen and near the hips even when the weight is stable. These changes often produce a softer, more protruding, abdomen which patients may interpret as fluid or evidence of disease.

The change in abdominal fat distribution increases the risk of cardiovascular disease.

Aging can blunt the manifestations of acute abdominal disease. Pain may be less severe, fever is often less pronounced, and signs of peritoneal inflammation, such as guarding and rebound tenderness, may be diminished or even absent.

See discussion of acute abdominal pain in Chapter 19, Abdomen, pp. 647–648.

Male and Female Genitourinary System; Prostate

As men age, sexual interest appears to remain intact, although frequency of intercourse appears to decline after age 75 years. Several physiologic changes accompany decreasing testosterone levels.¹⁶ Erections become more dependent on tactile stimulation and less responsive to erotic cues. The penis decreases in size, and the testicles drop lower in the scrotum. Pubic hair may decrease and become gray.

Protracted illnesses, more than aging, lead to decreased testicular size.

Erectile dysfunction (ED), or the inability to maintain an erection, affects approximately 50% of older men. Vascular causes are the most common, from both atherosclerotic arterial occlusive disease and corpora cavernosa venous leak.

Chronic diseases such as diabetes, hypertension, dyslipidemia, and smoking, as well as medication side effects, all contribute to the prevalence of ED.

In women, ovarian function usually starts to decline during the fifth decade; on average, menstrual periods cease between age 45 and 52 years. As estrogen stimulation falls, many women experience hot flashes, sometimes for up to 5 years. Symptoms range from flushing, sweating, and palpitations to chills and anxiety. Sleep disruption and mood changes are common. Women may report vaginal dryness, urge incontinence, or dyspareunia. Several vulvovaginal changes occur: Pubic hair becomes sparse as well as gray, and the labia and clitoris become smaller. The vagina narrows and shortens, and the vaginal mucosa becomes thin, pale, and dry, with loss of lubrication. The uterus and ovaries diminish in size. Within 10 years after menopause, the ovaries are usually no longer palpable. The suspensory ligaments of the adnexa, uterus, and bladder may also relax. Sexuality and sexual interest are often unchanged, particularly when women are untroubled by partner issues, partner loss, or unusual work or life stress.¹⁸

Age-related changes to the urinary system include decreased innervation and contractility of the detrusor muscle, loss of bladder capacity, urinary flow rate, and the ability to inhibit voiding.

The prevalence of urinary incontinence increases with age due to these age-related changes. Up to 55% of community-dwelling women aged ≥ 65 years and 30% of men report bladder leakage, increasing to 70% of long-term nursing home residents.¹⁹

In men, there is androgen-dependent proliferation of prostate epithelial and stromal tissue, termed *benign prostatic hyperplasia (BPH)*, that begins in the third decade, continues to the seventh decade, then appears to plateau.

Only half of men will have clinically significant enlargement and only half of those will report symptoms such as urinary hesitancy, dribbling, and incomplete emptying. These symptoms can often be traced to other causes like coexisting disease, use of medications, and lower urinary tract abnormalities.²⁰

Musculoskeletal System

Both men and women lose cortical and trabecular bone mass throughout adulthood; men more slowly, and women more rapidly after menopause.

These changes lead to increased risk of fracture.

Calcium resorption from bone, rather than diet, increases with aging as parathyroid hormone levels rise. Subtle losses in height begin soon after maturity; significant shortening is obvious by old age. Most loss of height occurs in the trunk and reflects thinning of the intervertebral discs leading to *kyphosis* and an increase in the anteroposterior diameter of the chest (Fig. 27-4). Added flexion at the knees and hips also contributes to shortened stature. These changes cause the limbs of an older adult person to look long in proportion to the trunk.

The kyphosis can be further aggravated and made more pronounced by shortening or even collapse of the vertebral bodies from osteoporosis.

With aging, there is a 30% to 50% decline in muscle mass in relation to body weight in both men and women, and ligaments lose some of their tensile strength. *Sarcopenia* is the loss of lean body mass and strength with aging.²¹ The causes of muscle loss are multifactorial, including inflammatory and endocrine changes as well as sedentary lifestyle.

Substantial evidence shows that strength training in older adults can slow or reverse this process.

Range of motion diminishes, in part due to osteoarthritis.

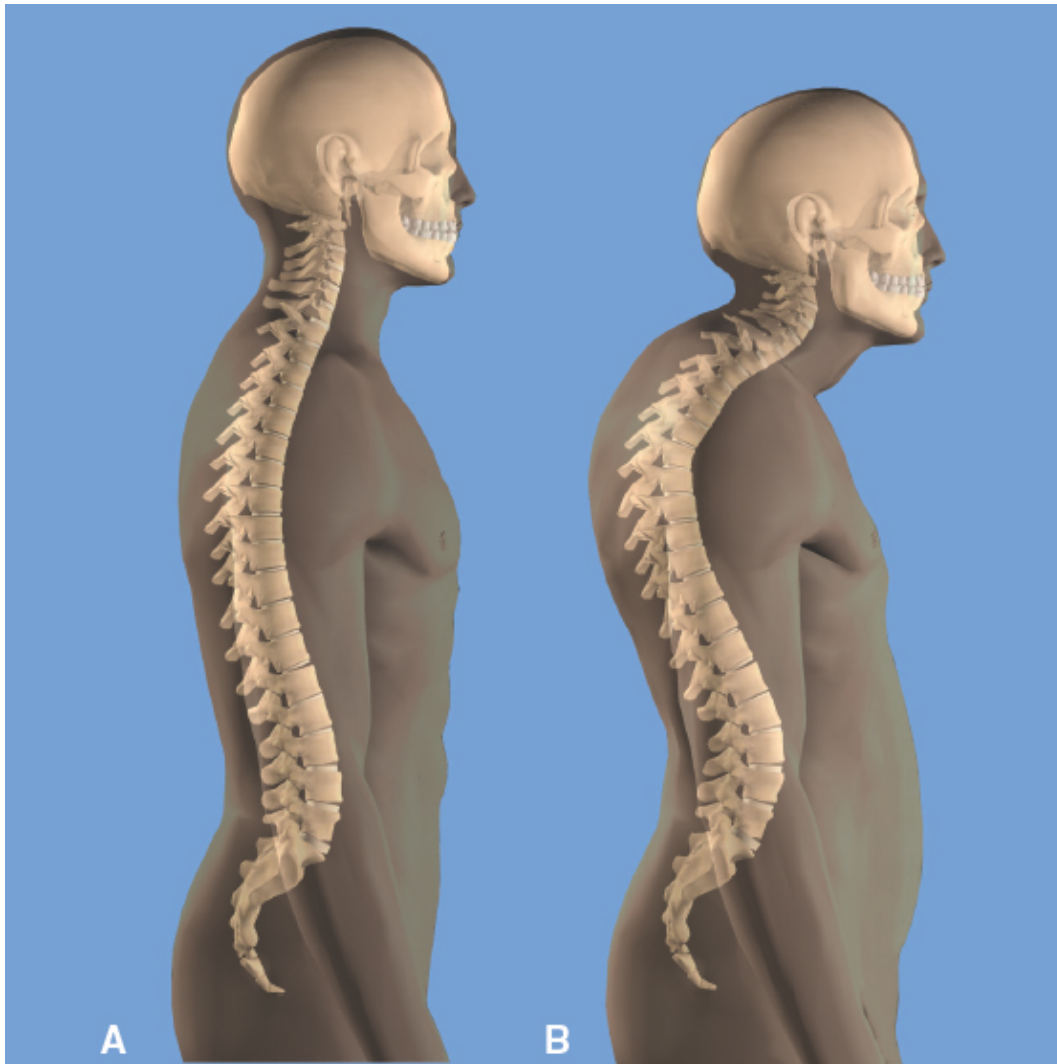

FIGURE 27-4. Aging changes in the vertebral column. **A.** Normal spinal column. **B.** Kyphosis. (Source: LifeART image copyright (c) 2019 Lippincott Williams & Wilkins. All rights reserved.)

Nervous System

Aging affects all aspects of the nervous system, from mental status to motor and sensory function and reflexes. Brain volume, cortical brain cells, and intrinsic regional connecting networks decrease, and both microanatomical and biochemical changes have been identified.²² Nevertheless, most older adults maintain their self-esteem and adapt well to their changing capacities and circumstances.

Mental Status.

Although older adults generally perform well on mental status examinations, they may display selected impairments, especially at advanced ages. Many older people complain about memory problems. This is usually from “*benign senescent forgetfulness*,” which can occur at any age. This common phenomenon usually manifests as difficulty recalling the names of people or objects or details of specific events.

Identifying benign senescent forgetfulness can allay fear of Alzheimer disease.

Older adults also retrieve and process data more slowly and take longer to learn new information. Their motor responses may slow and their ability to perform complex tasks may diminish. Diagnosis can be difficult because both mood disturbances and cognitive changes can alter the patient’s ability to recognize or report symptoms. It is important to recognize these conditions promptly to delay functional decline. Older patients are also more susceptible to *delirium*, a temporary state of confusion and inattention that may be the first clue to infection, problems with medications, or an underlying cognitive impairment.

Try to distinguish these age-related changes from manifestations of mental disorders that are prevalent in older adults like depression and dementia.

Review Chapter 9, Cognition, Behavior, and Mental Status, Screening for Depression, p. 255.

Mood.

Older adults experience the death of loved ones and friends, retirement from valued employment, diminution in income, and often growing social isolation in addition to physiologic changes and decreased physical capacity. Including the impact of these significant life events in the assessment of mood and affect and addressing these issues may improve the patient’s quality of life.

Review Chapter 9, Cognition, Behavior, and Mental Status, Mental Status Examination, pp. 265–266, and Table 9-3, Neurocognitive Disorders: Delirium and Dementia, p. 271.

Motor System.

Changes in the motor system are common. Older adults move and react with less speed and agility and skeletal muscles decrease in bulk. The hands of an older patient often look thin and bony due to atrophy of the interosseous muscles that leaves concavities or grooves. Muscle wasting tends to appear first between the thumb and the hand (first and second metacarpals), then affects the other metacarpals (see pp. 868–870). It may also flatten the thenar and hypothenar eminences of the palms. Arm and leg muscles can show signs of atrophy, exaggerating the apparent size of adjacent joints. Muscle strength, though diminished, is relatively well maintained.

Occasionally, older adults develop a benign essential tremor in the head, jaw, lips, or hands. These benign tremors are faster, disappear at rest, and without muscle rigidity.

Benign tremors may be confused with parkinsonism. Parkinsonian tremors are slightly slower and persist at rest, and with associated muscle rigidity.

See Chapter 24, Nervous System, Table 24-4, Tremors and Involuntary Movement, pp. 912–913.

If there are associated abnormal neurologic findings, or if atrophy and reflex changes are asymmetric, search for an explanation other than aging.

Position and Vibratory Sense; Reflexes.

Aging can also affect vibratory and position sense and reflexes. Older adults frequently lose some or all vibration sense in the feet and ankles (but not in the fingers or over the shins). Less commonly, position sense may diminish or disappear. The gag reflex may be decreased or absent. Abdominal reflexes may diminish or disappear. Ankle reflexes may be symmetrically decreased or absent, even when reinforced. Less commonly, knee reflexes are similarly affected. Partly because of musculoskeletal changes in the feet, the plantar responses become less obvious and more difficult to interpret.

HEALTH HISTORY: GENERAL APPROACH

As you interview older adults, you will need to modify your usual approach to obtaining the Health History. It calls for enhanced interviewing techniques and a special emphasis on certain topics not often emphasized or discussed with younger adults. As with all patients, your demeanor should convey respect, patience, and cultural awareness. **Be sure to elicit from older patients their preferred way of being addressed.**

See Chapter 1, Approach to the Clinical Encounter, pp. 5–9.

Communicating Effectively with Older Adults

First, take the time to adjust the environment of the office, hospital, or nursing home to put your patient at ease. Recall the physiologic changes in temperature regulation, and make sure that the environment is neither too cool nor too warm. Bright lighting helps compensate for changes in lens proteins and allows the older patient to see your facial expressions and gestures more clearly. Older adults require 30% more light for equivalent vision, and up five times brighter light in areas for reading and task completion.²³ However, ensure that no glare is emitted from light sources especially on highly polished surfaces. If possible, create gradual changes of light levels when coming in from outdoors. **Face the patient directly, sitting at eye level (Fig. 27-5).** Avoid focusing on personal electronic devices and minimize turning away from the patient to search or document in the electronic health record. Patients with quadriceps weakness benefit from chairs with higher seating and a wide stool with a handrail leading up to the examining table.



FIGURE 27-5. Conducting the health interview fully facing the patient and at eye level.

More than 50% of older adults have hearing deficits, especially for higher frequency tones (presbycusis), so choose a quiet room that is free of distractions or noise. Reduce the use of the public address system as much as possible. Reduce or turn off any background ambient noise such as a radio or television before you start the conversation. If appropriate, consider using a hearing amplifier which consists of a small portable microphone and speaker that amplifies your voice and connects to an earpiece inserted by the patient. Speak in low tones, and make sure the patient is using glasses, hearing aids, and dentures to assist with communication (Box 27-2).

Box 27-2. Tips for Communicating Effectively with Older Adults

- Provide a well-lit, moderately warm setting with minimal background noise, chairs with arms, and access to the examining table.
- Face the patient and speak in low tones; make sure the patient is using glasses, hearing devices, and dentures, if needed.
- Adjust the pace and content of the interview to the stamina of the patient; consider two visits for initial evaluations.
- Allow time for open-ended questions and reminiscing; include family and caregivers when indicated, especially if the patient has cognitive impairment.
- Make use of screening instruments, the clinical record, and reports from other health disciplines.
- Provide written instructions and make sure they are in large print and easy to read.
- Always give the patient an updated medication list that includes the name of the medication, dosage instructions, and why the medication is being prescribed.

Shaping the Content and Pace of the Visit

With older adults, rethink the traditional format of the visit. Older patients often measure their lives in terms of years left rather than years lived. They may reminisce about the past and previous experiences. By listening to these life reviews, you gain important insights that help you understand and support them as they work through painful feelings or recapture joys and accomplishments. At the same time, it is important to weigh the need to assess complex problems against the patient's endurance and possible fatigue.

To expand time for listening to the patient but prevent exhaustion, make ample use of brief and well-validated screening tools,²⁴ information from home visits and the clinical record, and reports from family members, caregivers, and other health disciplines. Consider dividing the initial assessment into two visits. Two or more shorter visits may be more productive to allow more time to respond to questions since explanations may be slow and lengthy.

See Box 27-6, 10-Minute Geriatric Screener, p. 1142.

Eliciting Symptoms from the Older Adult

Eliciting the history calls for an astute clinician: patients may accidentally or intentionally underreport symptoms; the presentation of acute illnesses may differ from younger patients; common symptoms may mask a geriatric syndrome; or patients may have cognitive impairment. Use simple sentences with prompts to elicit necessary information. For patients with severe cognitive impairments, confirm key symptoms with family members or caregivers in the patient's presence and with his or her consent. To avoid invalid assumptions, explore how older patients view themselves and their situations. Listen for their priorities and coping skills. These insights strengthen your partnerships with both patients and families as you evolve plans for care and treatment.

Underreporting.

Older patients tend to give more positive ratings to their overall health than younger adults, even when affected by disease and disability. Some are

reluctant to report their symptoms. Some are afraid or embarrassed; others try to avoid clinical expenses or the discomforts of diagnosis and treatment. Still others overlook their symptoms, thinking they are merely part of aging, or they may simply forget about them. To minimize delayed diagnosis and treatment, ask direct questions, use the well-validated geriatric screening tools, and consult with family members and caregivers.

Atypical Presentations of Illness.

Acute illnesses present differently in older adults. Older patients with infections are less likely to have fever. Older patients having a myocardial infarction are less likely to report chest pain and may commonly report symptoms atypical of myocardial infarction such as shortness of breath, palpitations, syncope, and confusion.²⁵ One-third of older adults with hyperthyroidism present with fatigue, weight loss, and tachycardia in lieu of the classic features of heat intolerance, sweating, and hyperreflexia.²⁶ Up to 35% present with new-onset atrial fibrillation.

In older adults, the prevalence of hyperthyroidism is 0.5% to 4% and of hypothyroidism, ~10% in men and 16% in women.²⁶

Hyperthyroidism increases the risk of osteoporosis, and, in affected women, the risk of hip and vertebral fractures increases threefold.

In older adults, hypothyroidism is most commonly caused by autoimmune thyroiditis (Hashimoto thyroiditis); fatigue, weakness, constipation, dry skin, and cold intolerance are often attributed to other conditions, medication side effects, or aging.

Geriatric Syndromes.

Managing an increasing number of interrelated conditions calls for recognizing the symptom clusters of different *geriatric syndromes*. A **geriatric syndrome** is “a multifactorial condition that involves the interaction between identifiable situation-specific stressors and underlying age-related risk factors, resulting in damage across multiple organ systems,” as shown in Figure 27-6.¹² These syndromes are strongly linked to functional decline. Examples include *functional impairment, frailty, delirium, depression, cognitive impairment, falls, and urinary incontinence*.

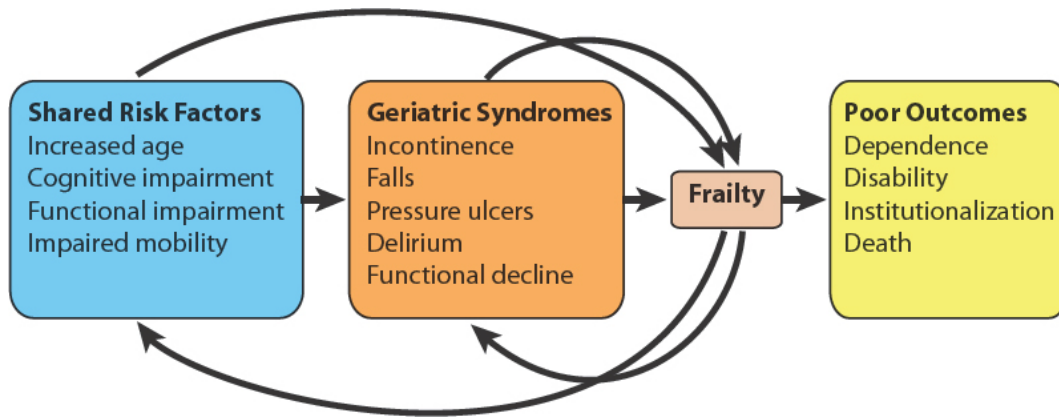

FIGURE 27-6. Interaction between geriatric syndromes and age-related risk factors resulting in poor outcomes.

Experts state that “evaluating functional status, frailty, and other geriatric syndromes while simultaneously addressing individual disease processes is at the heart of geriatric approach to primary care.” It is especially important to recognize these syndromes because symptoms may cluster in patterns unfamiliar to the patient.²⁷

These syndromes have been found in more than half of adults over age 65 years, in contrast to the conventional search in younger patients for a “single unifying diagnosis.”²⁸

Addressing Cultural Dimensions of Aging

As the older population grows larger, it will also grow more diverse, reflecting the demographic changes in the U.S. population as a whole over the last several decades (Box 27-3). Knowledge and skills about the cultural dimensions of aging are the cornerstone to improving health care for the rapidly growing number of older adults of diverse ethnic backgrounds. In fact, the demographic imperative for older adults can be called the *ethnogeriatric imperative*, “because by mid-century more than one in three older Americans is projected to be from one of the four populations designated as ‘minority’.”²⁹

Box 27-3. Geriatric Diversity—Projected 2060²

- In 2014, non-Hispanic single-race whites, blacks, and Asians accounted for 78%, 9%, and 4% of the U.S. older population, respectively. Hispanics (of any race) were 8% of

the older population.

- Projections indicate that by 2060 the composition of the older population will be 55% non-Hispanic white alone, 12% non-Hispanic black alone, and 9% non-Hispanic Asian alone. Hispanics will be 22% of the older population in 2060.
- While the older population will increase among all racial and ethnic groups, the older Hispanic population is projected to grow the fastest, from 3.6 million in 2014 to 21.5 million in 2060. This population is expected to be larger than the older non-Hispanic black alone population in 2060.
- The older non-Hispanic Asian alone population is also projected to experience rapid growth. In 2014, nearly 2 million older single-race non-Hispanic Asians lived in the United States; by 2060, this population is projected to be about 8.5 million.

The changing demographics of aging only hint at how older adults of different ethnicities experience suffering, illness, and decisions about their health care. Culture and socioeconomic attributes affect the epidemiology of illness and mental health, the process of acculturation in families, individual concerns about aging, choices about healers and when to pursue symptoms, the potential for misdiagnosis, and disparities in health outcomes.³⁰ Culture shapes beliefs about the entire spectrum of aging: work and retirement, perceptions of health and illness, the utility of medications, use of health care proxies, and preferences about dying, to name just a few. [Improving competence in care for diverse older populations is a critical step in improving health outcomes.](#)

[Aging racial/ethnic minority populations have poorer health outcomes in cardiovascular disease, diabetes, cancer, asthma, and human immunodeficiency virus/acquired immunodeficiency syndrome as well as shorter life spans.³¹](#)

Experts recommend letting patients establish their cultural identity by exploring four key areas during the interview:

- the individual's cultural identity;
- cultural explanations of the individual's illness;
- cultural factors related to the psychosocial environment and levels of function; and
- cultural elements in the clinician–patient relationship.

Learn to convey respect to older adults through culturally specific nonverbal communication. Direct eye contact or handshaking, for example, may not be culturally appropriate. Identify critical life experiences from the country of origin or migration history that affect the patient's outlook and psyche. Ask about family decision making, spiritual advisors, and traditional healers and practices. [Cultural values particularly affect decisions about the end of life.](#)

[See Table 27-2, Interviewing Older Adults: Enhancing Culturally Appropriate Care, p. 1167.](#)

[See Chapter 1, Approach to the Clinical Encounter, Demonstrating Cultural Humility—A Changing Paradigm, pp. 6–10.](#)

Older adults, family, and even an extended community group may make these decisions with or for the older patient. Such group decision making is quite different from the focus on individual autonomy and informed consent featured in contemporary health care settings. Eliciting the stresses of migration and acculturation, using medical interpreters effectively, enlisting “patient navigators” from the family and community, and accessing culturally validated assessment tools will help you provide empathic care of older adults.

[See Chapter 2, Interviewing, Communication, and Interpersonal Skills, on working with medical interpreters, pp. 50–51.](#)

Special Areas of Concern When Assessing Older Adults

- Functional impairments in activities of daily living and instrumental activities of daily living
- Medication management
- Smoking
- Alcohol
- Nutrition

Other areas of concern among older adults are addressed in more detail in the following sections:

- Acute and persistent pain ([Chapter 8](#), General Survey, Vital Signs, and Pain, p. 232)
- Cognitive impairment ([Chapter 9](#), Cognition, Behavior, and Mental Status, p. 249)
- Urinary incontinence ([Chapter 19](#), Abdomen, p. 630)
- Falls ([Chapter 23](#), Musculoskeletal System, p. 823)

Symptoms in the older adult can have many meanings and interconnections, as seen with the geriatric syndromes. Approach these areas with extra thoroughness and sensitivity, always with the goal of helping your older patients to maintain their optimal level of function and well-being.

See [Box 27-6](#), 10-Minute Geriatric Screener, pp. 1142–1143.

Functional Impairments in Activities of Daily Living and Instrumental Activities of Daily Living

The daily activities of older adults, especially those with chronic illness, provide an important baseline for future evaluations. First, ask about how well the patient performs the **activities of daily living (ADLs)**, which consist of six basic self-care abilities—bathing, dressing, toileting, transferring, continence, and feeding. Then, move on to higher level functions, the **instrumental activities of daily living (IADLs)**—using the telephone, shopping, preparing food, housekeeping, laundry, transportation, taking medicine, and managing money.

Can the patient perform these activities independently, does he or she need some help, or is the patient entirely dependent on others?

Start with open-ended questions like “Tell me about your typical day” or “Tell me about your day yesterday.” Then probe for more detail . . . “You got up at 8 AM? How is it getting out of bed? . . . What did you do next?” Ask if activity levels have changed, who is available for help, and what helpers or caregivers actually do. [Remember that assessing the patient’s safety is a clinical priority.](#)

Review the ADLs and IADLs in [Chapter 3](#), Health History, p. 107.

Medication Management

The magnitude of adverse drug events leading to hospitalization and poor patient outcomes underscores the importance of a thorough medication history (Box 27-4). Adults over age 65 years receive approximately 30% of all prescriptions.^{32,33} Almost 40% take five or more prescription drugs daily. Older adults have more than 50% of all reported adverse drug events causing hospital admission, reflecting pharmacodynamic changes in the distribution, metabolism, and elimination of drugs that place them at increased risk. Medications are the single most common modifiable risk factor associated with falls.

Review strategies for avoiding **polypharmacy**.^{33,34} Keep the number of drugs prescribed to a minimum and “start low and go slow” with respect to dosing. Learn about drug–drug interactions and consult the *2019 AGS Beers Criteria*, widely used by health care providers, educators, and policymakers. In addition to a list of hazardous drugs for older adults, this new criteria now include lists of select drugs that should be avoided or have their dose adjusted based on the individual’s kidney function and select drug–drug interactions documented to be associated with harms in older adults.^{35,36}

Box 27-4. Improving Medication Safety among Older Adults³⁷

- Perform a thorough *medication history* includes name, dose, frequency, and the *patient’s view* of the reason for taking each drug. Ask the patient to bring in all medication bottles and over-the-counter products to develop an accurate medication list.
- Complete a *medication reconciliation* at every visit especially after care transitions.
- Explore all components of *polypharmacy*—a major cause of morbidity—including suboptimal prescribing, concurrent use of multiple drugs, underuse, inappropriate use, and nonadherence.
- Ask specifically about over-the-counter products; vitamin and nutritional supplements; and mood-altering drugs such as opioids, benzodiazepines, and recreational substances.³⁸
- Assess medications for drug interactions.

Smoking

Smoking is harmful at all ages. At each visit, advise smokers, approximately 9.5% of older adults, to quit.³⁹ The commitment to stop smoking may take

time, but quitting is crucial for reducing the risk of heart disease, pulmonary disease, malignancy, and loss of daily function.

Alcohol

Recommended drinking limits are lower for adults over age 65 years due to physiologic changes that alter alcohol metabolism, frequent comorbid illness, and risk of drug interactions. **Older adults should have no more than 2 drinks on any one day or 7 drinks a week.**⁴⁰ More than 40% of adults over age 65 years drink alcohol, about 4.5% are binge-drinkers, and 2% to 4% may have abuse or dependence.^{41,42} More than 14% of older adults exceed the recommended limits.⁴³ When health status is taken into account, more than 53% have harmful or hazardous drinking. From 10% to 15% of older patients in primary care practices and up to 38% of hospitalized older adults are reported to have problem drinking.⁴⁴ Despite the high prevalence of alcohol-related problems, rates of detection and treatment are low. **Screening all older adults for harmful alcohol use is especially important due to adverse interactions with most medications and exacerbation of comorbid illnesses, including cirrhosis, gastrointestinal bleeding or reflux disease, gout, hypertension, diabetes, insomnia, gait disorders, and depression in up to 30% of older patients.**⁴²

Watch for clues of excess alcohol consumption (**Box 27-5**) especially in patients with recent bereavement or losses, pain, disability or depression, or a family history of alcohol disorders.

See Chapter 3, Health History to review the approach to eliciting information regarding smoking and alcohol habits, p. 94.

Box 27-5. Clues to Alcohol-Use Disorders in Older Adults⁴²

- Memory loss, cognitive impairment
- Depression, anxiety
- Neglect of hygiene, appearance
- Poor appetite, nutritional deficits
- Sleep disruption
- Hypertension refractory to therapy
- Blood sugar control problems
- Seizures refractory to therapy
- Impaired balance and gait including falls

- Recurrent gastritis and esophagitis
- Difficulty managing warfarin dosing
- Use of other substances that may lead to addiction such as sedatives or opioid analgesics, illicit drugs, nicotine

Nutrition

Taking a dietary history and using nutritional screening tools often reveal nutritional deficits. Prevalence of undernutrition increases with age, affecting up to 10% of nursing home residents and up to 50% of older patients at hospital discharge.⁴⁵ Recent data suggest that only 30% to 40% meet recommended guidelines for daily intake of fruit and vegetables.⁴⁶ Older adults with chronic diseases are particularly vulnerable, especially those with poor dentition, oral or gastrointestinal disorders, depression or other psychiatric illness, and drug regimens that affect appetite and oral secretions.

See Chapter 6, Health Maintenance and Screening, Nutrition Screening, pp. 174–175.

SPECIAL TOPICS IN OLDER ADULT CARE

Frailty

Frailty is a multifactorial geriatric syndrome characterized by an age-related lack of adaptive physiologic capacity occurring even in the absence of identifiable illness. Frailty typically signifies loss of muscle mass, decreased energy and exercise intolerance, and decreased physiologic reserve, with increasing vulnerability to physiologic stressors. Studies generally use one of two definitions. The narrower definition is based solely on physical conditions such as weight loss, exhaustion, weakness, slowness, and low physical activity; the broader definition also includes mood, cognition, and incontinence. Overall prevalence of frailty in community-dwelling adults is ~10%, but reports of prevalence range from 4% to 59% depending on the definition and measurement indexes used.^{47–49}

Advance Directives and Palliative Care

Many older patients are interested in discussing end-of-life decisions and would like providers to initiate these discussions *before the onset of serious illness*.⁵⁰ *Advance care planning* involves several tasks: providing information, clarifying the patient's preferences, and identifying the surrogate decision maker. You can begin this discussion by linking these decisions to a current illness or experiences with relatives or friends. Ask the patient about "Do Not Resuscitate" orders specifying life support measures "if the heart or lungs were to stop or give out." Also encourage the patient to designate in writing a health care proxy or durable power of attorney for health care, "someone who can make decisions reflecting your wishes in cases where you are unable to or in an emergency."

See also Chapter 2, Interviewing, Communication, and Interpersonal Skills, Patient with Altered Cognition, p. 56, and Death and the Dying Patient, p. 68.

Roughly half of hospitalized older adults require surrogate decision making within 48 hours of admission. Common topics include life-sustaining care, surgeries and procedures, and discharge planning.⁵¹ Conversations about life care choices help patients and their families prepare openly and in advance for a peaceful death. Pursue these discussions during office visits rather than in the stressful environment of the emergency department or intensive care unit.

Experts note that *advance care directives* can be more flexible, depending on the situation. These directives "may range from general statements of values to such specific orders as do not resuscitate (DNR), do not intubate (DNI), do not hospitalize, do not provide artificial hydration or nutrition, or do not administer antibiotics. Different situations, including different stages of health and illness, demand different types of advanced care directives, and thus require both different conversations and different training in leading such discussions."⁵² Moreover, always consult patients with capacity about current options because their decisions supersede prior written instructions.

For patients with advanced or terminal illnesses, include the review of advanced directives in an overall plan for *palliative care*. **Palliative care** encompasses the alleviation of pain and suffering and the promotion of optimal quality of life across all phases of treatment, including curative

interventions and rehabilitation (Fig. 27-7). Its goals are “to consider the physical, mental, spiritual, and social well-being of patients and their families in order to maintain hope while ensuring patient dignity and respecting autonomy” both for patients with serious illnesses and for patients considering hospice care at the end of life.⁵³ To ease patient and family distress, use effective communication skills: Make good eye contact; ask open-ended questions; respond to anxiety, depression, or changes in the patient’s affect; show empathy; and be sure to consult caregivers.

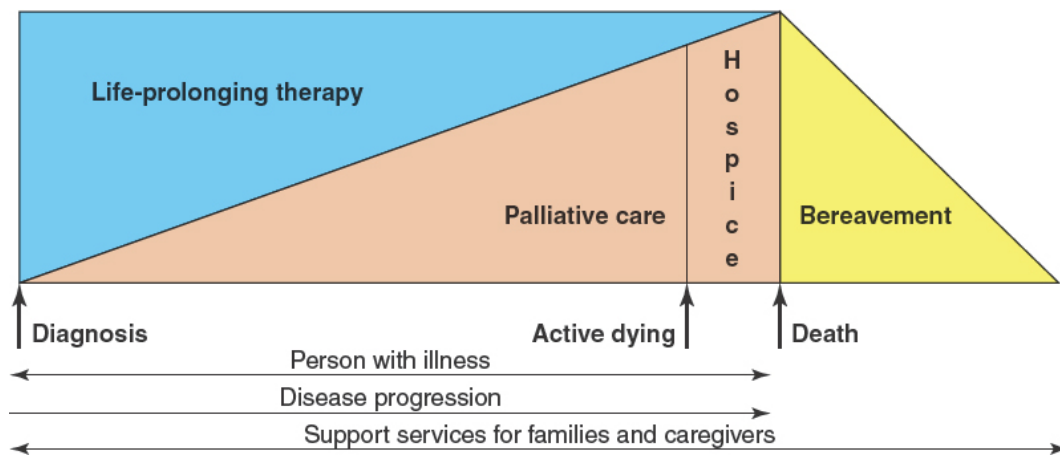

FIGURE 27-7. The place of palliative care within the course of illness. (From Burggraf V et al. *Healthy Aging: Principles and Clinical Practice for Clinicians*. Wolters Kluwer; 2015, Fig. 29-1.)

PHYSICAL EXAMINATION: GENERAL APPROACH

As you have observed in the previous sections, the assessment of the older adult has several unique features compared to the customary format of gathering the health history. Because of its importance to older adult health, the physical examination has a distinct focus on functional assessment. Therefore, the Techniques of Examination section will start with the functional assessment. Following this are the components of the “head-to-toe” examination, tailored to the older adult.

TECHNIQUES OF EXAMINATION

Assessing Functional Status

All visits are opportunities to promote the patient's independence and optimal level of function. Although the specific goals of care vary from patient to patient, preserving the patient's functional status is of primary importance. *Functional status* is the ability to perform tasks and fulfill social roles associated with daily living across a wide range of complexity. Establishing functional status provides a baseline for making interventions that optimize the patient's level of function and for identifying geriatric syndromes that can be treated or delayed.

Your assessment of functional status begins as the patient enters the room. The *10-Minute Geriatric Screener* is one of several validated and time-efficient performance-based assessment tools (Box 27-6). It is brief, has high interrater agreement, and can be easily used by office staff.⁵⁴ It covers three important areas: cognitive, psychosocial, and physical functions. It includes vision, hearing, and questions about urinary incontinence, an often-hidden source of social isolation and distress.

Box 27-6. 10-Minute Geriatric Screener⁵⁴

Problem	Screening Measure	Positive Screen
Vision	Two parts: Ask: "Do you have difficulty driving, or watching television, or reading, or doing any of your daily activities because of your eyesight?" If yes, then: Test each eye with Snellen chart while the patient wears corrective lenses (if applicable).	Yes to question and inability to read >20/40 on Snellen chart
Hearing	Use audioscope set at 40 dB Test hearing using 1,000 and 2,000 Hz.	Inability to hear 1,000 or 2,000 Hz in both ears or either of these frequencies in one ear
Leg mobility—Timed Get Up and Go (TUG) test	Time the patient after asking: "Rise from the chair. Walk 10 feet briskly, turn, walk back to the chair, and sit down."	Unable to complete task in 10 seconds

Urinary incontinence	Two parts: Ask: "In the last year, have you ever lost your urine and gotten wet?" If yes, then ask: "Have you lost urine on at least 6 separate dates?"	Yes to both questions
Nutrition/weight loss	Two parts: Ask: "Have you lost 10 lb over the past 6 months without trying to do so?" Weigh the patient.	Yes to the question or weight <100 lb
Memory	Three-item recall	Unable to remember all three items after 1 minute
Depression	Ask: "Do you often feel sad or depressed?"	Yes to the question
Physical disability	Six questions: Are you able to . . . : "Do strenuous activities like fast walking or bicycling?" "Do heavy work around the house like washing windows, walls, or floors?" "Go shopping for groceries or clothes?" "Get to places out of walking distance?" "Bathe, either a sponge bath, tub bath, or shower?" "Dress, like putting on a shirt, buttoning and zipping, or putting on shoes?"	No to any of the questions

For identifying causes of transient incontinence, the DIAPPERS mnemonic may be helpful:

- Delirium,
- Infection (e.g., urinary tract infection),
- Atrophic urethritis or vaginitis,
- Pharmaceuticals (e.g., diuretics, anticholinergics, calcium channel blockers, opioids, sedatives, alcohol),
- Psychological disorders (e.g., depression),
- Excessive urine output (e.g., heart failure, uncontrolled diabetes),
- Restricted mobility (e.g., hip fracture, environmental barriers, restraints),
- Stool impaction.^{55,56}

General Survey

As the patient enters the room, how does the patient walk to the chair? Move onto the examining table? Are there changes in posture or involuntary movements? Note the patient's hygiene and dress. Assess the patient's apparent state of health, degree of vitality, and mood and affect. As you talk with the patient, decide if screening for cognitive changes is needed.

Undernutrition, slowed motor performance, loss of muscle mass, or weakness suggests frailty.

Kyphosis or abnormal gait can impair balance and increase risk of falls.

Flat or impoverished affect is seen in depression, Parkinson disease, and Alzheimer disease.

Vital Signs

Measure blood pressure using recommended techniques (see pp. 1124–1125), checking for increased SBP and *widened pulse pressure*, defined as SBP minus DBP. With aging, SBP and peripheral vascular resistance increase, whereas DBP decreases. For adults aged ≥ 60 years, the eighth Joint National Committee (JNC8) recommends blood pressure targets of $\leq 150/90$ but notes that if treatment results in SBP < 140 and is “well tolerated and without adverse effects to health or quality of life, treatment does not need to be adjusted.”⁵⁷ However, in the “oldest old,” those aged 80 years and older, other experts cite studies showing that blood pressure targets of 140 to $< 150/70$ to 80 appear optimal for notable reductions in stroke, cardiovascular events, and all-cause mortality.^{58–61}

Isolated systolic hypertension (SBP ≥ 140 mm Hg with DBP < 90 mm Hg) after age 50 years and pulse pressure ≥ 60 increase risk of stroke, renal failure, and heart disease.⁶²

Assess the patient for *orthostatic or postural hypotension*, defined as a drop in SBP of ≥ 20 mm Hg or DBP of ≥ 10 mm Hg within 3 minutes of standing. Measure blood pressure and heart rate in two positions: supine after the patient rests for up to 10 minutes; then within 3 minutes after standing up.

Orthostatic hypotension occurs in 20% of older adults and in up to 50% of frail nursing home residents, especially when they first

get up. Symptoms include lightheadedness, weakness, unsteadiness, visual blurring, and, in 20% to 30% of patients, syncope. Causes include medications, autonomic disorders, diabetes, prolonged bed rest, volume depletion, amyloidosis, postprandial state, and cardiovascular disorders.^{63–66}

Measure heart rate, respiratory rate, and temperature. The apical heart rate often allows better detection of arrhythmias in older patients than does the radial pulse. Use thermometers accurate for lower temperatures. Obtain oxygen saturation using a pulse oximeter.

Respiratory rate ≥ 25 breaths per minute points to lower respiratory infection, heart failure, and chronic obstructive pulmonary disease exacerbation.

Hypothermia is more common in older patients.

Weight and height are especially important among older adults and are needed for calculation of the BMI. Weight is also a key clinical measure for patients with heart failure and chronic kidney disease. Weight should be measured at every visit, preferably with footwear removed.

Low weight is a key indicator of poor nutrition, seen in depression, alcoholism, cognitive impairment, malignancy, chronic organ failure (cardiac, renal, pulmonary), medication use, social isolation, poor dentition, and poverty. Rapidly increasing daily weights occur in fluid overload.

Skin, Hair, and Nails

Note physiologic changes of aging, such as thinning, loss of elastic tissue and turgor, and wrinkling. Skin may be dry, flaky, rough, and often itchy (*asteatosis*), with a latticework of shallow fissures that creates a mosaic of small polygons, especially on the legs.

Observe any patchy changes in color. Check the extensor surface of the hands and forearms for white depigmented patches, or *pseudoscars*, and for well-demarcated vividly purple macules or patches, *actinic purpura*, that may fade after several weeks (Fig. 27-8).

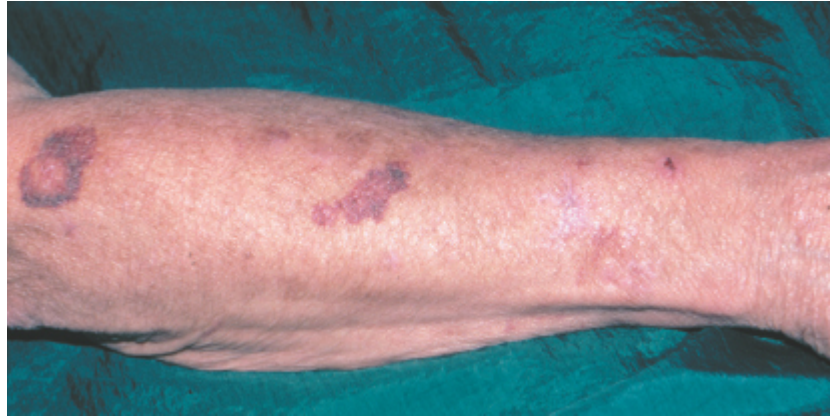

FIGURE 27-8. Actinic purpura on forearm.

Look for changes from sun exposure. Areas of skin may appear weather beaten, thickened, yellowed, and deeply furrowed; there may be *actinic lentigines*, or “liver spots,” and *actinic keratoses*, superficial flattened papules covered by a dry scale (Fig. 27-9).

Distinguish such lesions from a basal cell carcinoma, a translucent nodule that spreads and leaves a depressed center with a firm elevated border, and squamous cell carcinoma, a firm reddish-appearing lesion often emerging in a sun-exposed area. A dark raised asymmetric lesion with irregular borders may be a melanoma.

See Chapter 10, Skin, Hair, and Nails, Tables 10-4, 10-5, and 10-6, pp. 313–319, assessment of rough, pink, and brown lesions and related carcinomas.



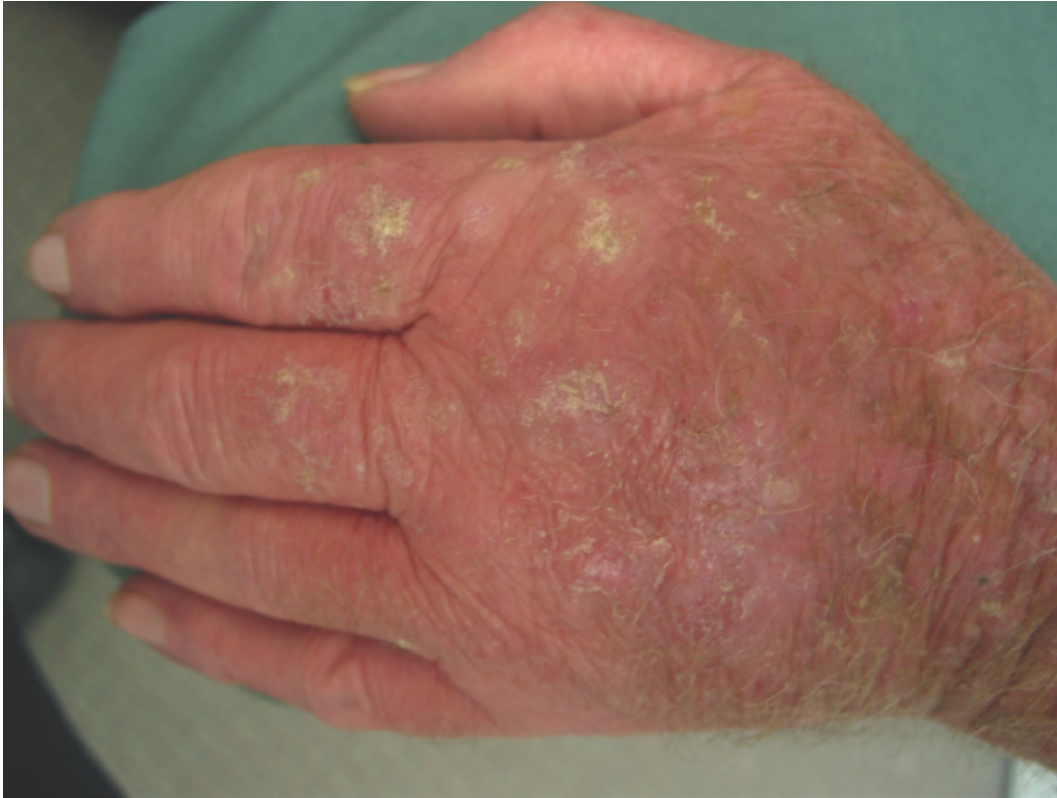

FIGURE 27-9. Actinic keratoses on dorsum of hand. (Image provided by Stedman's.)

Inspect for the benign lesions of aging, namely *comedones*, or blackheads, on the cheeks or around the eyes; *cherry angiomas*, which often appear early in adulthood; and *seborrheic keratoses*, raised yellowish lesions that feel greasy and velvety or warty.

Vesicular lesions occurring in a dermatomal distribution are suspicious for herpes zoster from reactivation of latent varicella-zoster virus in the dorsal root ganglia. Risk increases with age and impaired cell-mediated immunity.^{67,68}

In older bed-bound patients, especially those emaciated or neurologically impaired, inspect the skin for damage or ulceration on the sacral and perianal areas, the lower back, heels, and elbows where pressure ulcers commonly occur.

Pressure ulcers arise from obliteration of arteriolar and capillary blood flow to the skin or from shear forces during movement across sheets or when lifted upright incorrectly.

See Chapter 10, Skin, Hair, and Nails, Table 10-13, Pressure Injuries, pp. 331–332.

Examine the hair and scalp. Note the distribution, texture, and quantity of hair. Also assess the nails for color or thickening.

Alopecia, or hair loss, can be diffuse, patchy, or total. Male and female pattern hair loss are normal with aging.

Eyes

Inspect the eyelids, the bony orbit, and the eye. The eye may appear recessed from atrophy of fat in the surrounding tissues. Observe any *senile ptosis* arising from weakening of the levator palpebrae, relaxation of the skin, and increased weight of the upper eyelid. Check the eyelashes in the lower lids to see whether they are directed toward the eye (**entropion**). This causes the eyelashes and skin of the eyelid to rub against the cornea and conjunctiva causing irritation. Also describe any sagging and outward turning of the lower eyelid and eyelashes (**ectropion**) which can lead to excessive tearing, crusting of the eyelid, mucous discharge, and irritation of the eye.^{69,70} Note yellowing of the sclera, and *arcus senilis*, a benign whitish ring around the limbus.

See Chapter 12, Eyes, Table 12-3, Variations and Abnormalities of the Eyelids, p. 385, and Table 12-5, Opacities of the Cornea and Lens, p. 387.

Test the best-corrected visual acuity in each eye, using a pocket Snellen chart or wall-mounted chart. Note any *presbyopia*, the loss of near vision arising from decreased elasticity of the lens related to aging.

One in three adults suffers some form of visual loss by age 65 years.⁷¹

Test pupillary constriction to light, both the direct and consensual response and during the near response. Then swing the light beam several times between the right and left eyes. Test the six directions of gaze. Except for possible impairment in upward gaze, extraocular movements should remain intact.

If the pupil dilates as the light swings over, a relative afferent pupillary defect is present, which is suspicious for optic nerve disease. Refer to an ophthalmologist.

Using your ophthalmoscope, carefully examine the lenses and fundi.

The prevalence of cataracts, glaucoma, and macular degeneration all increases with aging.

Using the ophthalmoscope beam, check at 1 to 2 ft for a red reflex. With the ophthalmoscope lens at +10 diopters, inspect each lens close to the eye for opacities. Do not depend on the flashlight alone because the lens may look clear superficially.

See Chapter 12, Eyes, Table 12–5, Opacities of the Cornea and Lens, p. 387.

Retinal microvascular disease is linked to cerebral microvascular changes and cognitive impairment.^{72,73}

In older adults, the fundi lose their youthful shine and light reflections, and the arteries look narrowed, paler, straighter, and less brilliant. Assess the cup-to-disc ratio, usually 1:2 or less.

An increased cup-to-disc ratio suggests primary open angle glaucoma (POAG), caused by irreversible optic neuropathy and leading to loss of peripheral and central vision and blindness (Fig. 27-10). Prevalence of POAG is four to five times higher in adults with African and Latino ancestry. People of Asian descent are more prone to develop angle-closure glaucoma and normal-tension glaucoma.^{74,75}

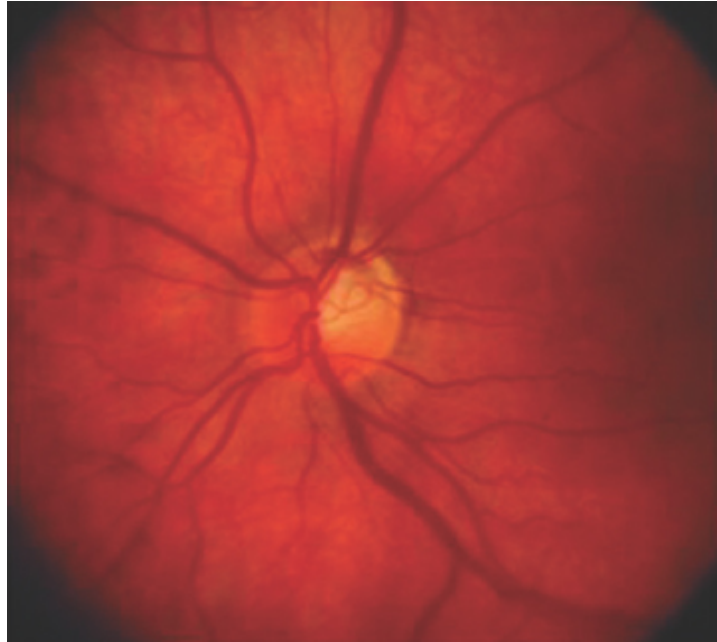

FIGURE 27-10. Fundus with increased cup-to-disc ratio (“disc cupping”) due to glaucoma.

Inspect the fundi for colloid bodies causing alterations in pigmentation, called *drusen*. Drusen may be hard and sharply defined, or soft and confluent with altered pigmentation.

Macular degeneration causes poor central vision and blindness (Fig. 27-11).⁷⁶ Types include dry atrophic (more common but less severe) and wet exudative, or neovascular. See Table 12-12, Light-Colored Spots in the Fundi, p. 394.

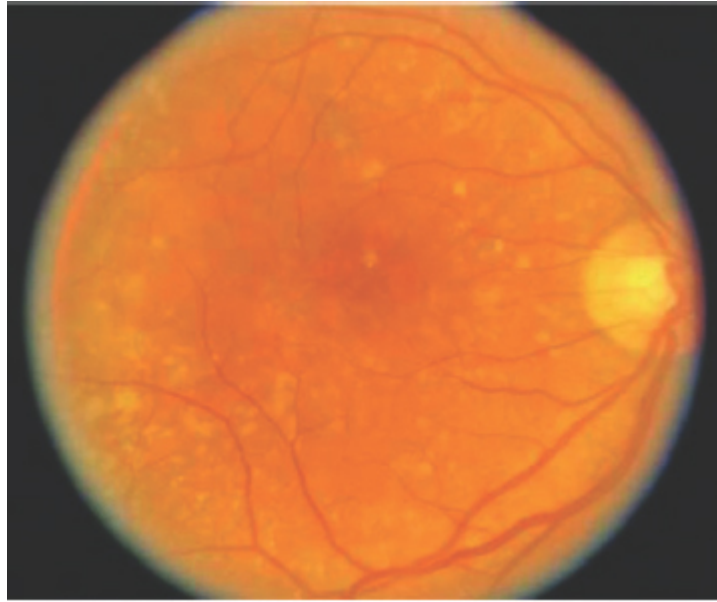

FIGURE 27-11. Fundus with age-related macular degeneration. Notice the “drusen spots” located centrally.

Ears

Test hearing by occluding one ear and using the whispered voice technique or an **audioscope**. Be sure to inspect the ear canals for cerumen because removal can quickly improve hearing. Asking if hearing loss is present is an effective screening method. Proceed to audiometry for those saying yes; check acuity to whispered voice for saying no.⁷⁷

See Chapter 13, Ears and Nose for techniques for testing hearing, pp. 396–399.

Mouth and Teeth

Examine the oral cavity for odor, appearance of the gingival mucosa, any caries, mobility of the teeth, and adequacy of saliva. Inspect closely for lesions on any of the mucosal surfaces. Ask the patient to remove dentures so that you can check the gums for denture sores.

Malodor points to poor oral hygiene, periodontitis, and caries. Gingivitis accompanies periodontal disease. Dental plaque and cavitation may cause caries. For increased tooth mobility from abscesses or advanced caries, consider removal to prevent

aspiration. Decreased salivation results from medication effects, radiation, Sjögren syndrome, or dehydration. Oral tumors can cause lesions, usually on the lateral margins of the tongue and floor of the mouth.^{78,79}

Neck

Continue with your usual examination of the thyroid gland and lymph nodes.

In older adults, common causes of hyperthyroidism are Graves disease and toxic multinodular goiter. Causes of hypothyroidism include autoimmune thyroiditis, followed by drugs, neck radiotherapy, thyroidectomy, or radioiodine ablation.²⁶

Thorax and Lungs

Complete the usual examination, observing for subtle signs of changes in pulmonary function.

Increased anteroposterior diameter, purse-lipped breathing, and dyspnea with talking or minimal exertion suggest chronic obstructive pulmonary disease.⁸⁰

Cardiovascular System

Review your findings from measurement of the blood pressure and heart rate.

Isolated systolic hypertension and a widened PP are cardiac risk factors, prompting a search for left ventricular hypertrophy (LVH).

Begin by inspecting the jugular venous pressure. Palpate the carotid upstrokes and auscultate for carotid bruits.

A tortuous atherosclerotic aorta can raise pressure in the left jugular veins by impairing emptying into the right atrium. A tortuous aorta can also cause kinking of the carotid artery low in the neck on the right, chiefly in women with hypertension, which can be mistaken for a carotid aneurysm.

Carotid bruits can occur in aortic stenosis. The presence of bruits from carotid stenosis increases risk of ipsilateral stroke.

Assess the point of maximal impulse (PMI), then auscultate S₁ and S₂. Listen also for the extra sounds of S₃ and S₄.

A sustained PMI is present in LVH; a diffuse PMI and an S₃ signal left ventricular dilatation from heart failure or cardiomyopathy (see pp. 1127–1128).⁸⁰ An S₄ often accompanies hypertension.

Beginning in the second right interspace, listen for cardiac murmurs in all areas of auscultation (see p. 1128). Describe the timing, shape, location of maximal intensity, radiation, intensity, pitch, and quality of each murmur you detect.

A systolic crescendo–decrescendo murmur in the second right interspace suggests aortic sclerosis or aortic stenosis, seen, respectively, in up to 40% and 2% to 3% of community-dwelling older adults. Both are associated with an increased risk of cardiovascular disease and death.^{81,82}

A harsh holosystolic murmur at the apex radiating to the axilla suggests mitral regurgitation, the most common murmur in older adults.

Breasts and Axillae

Palpate the breasts carefully for lumps or masses. Include palpation of the tail of Spence that extends into the axilla. Examine the axillae for lymphadenopathy. Note any scaly, vesicular ulcerated lesions on or near the nipple.

Any lumps or masses in older women, and, more rarely, in older men, mandate further investigation for possible breast cancer.

Peripheral Vascular System

Carefully palpate the brachial, radial, femoral, popliteal, and pedal pulses. Confirm diminished or absent pulses findings with an ankle–brachial index (ABI).

Diminished or absent pulses are present in peripheral arterial disease (PAD) with an ABI <0.9 . The ABI has a sensitivity of 70% and specificity of 90%. In patients with PAD, 30% to 60% report no leg symptoms.⁸³

See Chapter 17, Peripheral Vascular System, Ankle–Brachial Index, p. 578.

Abdomen

Inspect the abdomen for masses or visible pulsations. Auscultate for bruits over the aorta and the renal and femoral arteries. Palpate to the right and left of the midline for aortic pulsations. Try to assess the width of the aorta by pressing more deeply on each of its lateral margins (see p. 1148).

Abdominal bruits are suspicious for atherosclerotic vascular disease.

A widened aorta of ≥ 3 cm and pulsatile mass occur in abdominal aortic aneurysm, especially in older male smokers.

Female Genitalia and Pelvic Examination

Take the time to explain your plans for the examination and arrange for careful patient positioning.⁸⁴ You may need help from an assistant to move the older woman onto the examining table, then into the lithotomy position. Raising the head of the table may make her more comfortable. For the woman with arthritis or spinal deformities who cannot flex her hips or knees, an assistant can gently raise and support the legs, or help the woman into the left lateral position.

Inspect the vulva for changes related to menopause such as thinning of the skin, loss of pubic hair, and decreased distensibility of the introitus. Identify any labial masses.

Bluish swellings may be varicosities. Bulging of the anterior vaginal wall below the urethra may be an urethrocele or urethral diverticulum.

Benign masses include condylomata, fibromas, leiomyomas, and sebaceous cysts. See [Chapter 21](#), Female Genitalia, [Table 21-2](#), Bulges and Swellings of the Vulva, Vagina, and Urethra, p. 720.

Inspect for any vulvar erythema.

Erythema with satellite lesions results from Candida infection; erythema with ulceration or a necrotic center is suspicious for vulvar carcinoma. Multifocal reddened lesions with white scaling plaques occur in extramammary Paget disease, a form of intraepithelial adenocarcinoma.

Inspect the urethra for caruncles or prolapse of fleshy erythematous mucosal tissue at the urethral meatus. Note any enlargement of the clitoris.

Clitoral enlargement may accompany androgen-producing tumors and use of androgen creams.

Spread the labia, press downward on the introitus to relax the levator muscles, and gently insert the speculum after moistening it with warm water or a water-soluble lubricant. If you find severe vaginal atrophy, a gaping introitus, or an introital stricture from estrogen loss, you will need to change the size of the speculum.

The thin patchy atrophic white plaques of lichen sclerosus are more common in postmenopausal women and may be precancerous.⁸⁵

Inspect the vaginal walls, which may be atrophic, and the cervix. Note any thin cervical mucus or vaginal or cervical discharge.

Estrogen-stimulated cervical mucus with ferning is seen in use of hormone replacement therapy, endometrial hyperplasia, and estrogen-producing tumors.

Discharge may accompany vaginitis or cervicitis. See Chapter 21, Female Genitalia, Table 21-3, Vaginal Discharge, p. 721.

If indicated, use an endocervical brush (or less commonly, a wooden spatula) to obtain endocervical cells for the Pap smear. Consider using a blind swab if the atrophic vagina is too small.

After removing the speculum, ask the patient to bear down to detect uterine prolapse or a cystocele, urethrocele, or rectocele.

See Chapter 21, Female Genitalia, Table 21-7, Positions of the Uterus, p. 724, and Table 21-8, Abnormalities of the Uterus, p. 725.

Perform the bimanual examination. Check the motion of the cervix and palpate for any uterine or adnexal masses.

Mobility of the cervix is restricted with inflammation, malignancy, or surgical adhesion.

Enlarging uterine fibroids, or leiomyomas, can be normal or malignant leiomyosarcoma; ovarian masses or enlargement are seen in ovarian cancer.

Perform the rectovaginal examination if indicated. Assess for uterine and adnexal irregularities through the anterior rectal wall and check for rectal masses. Change gloves after the bimanual examination so that no blood is present on your gloves when you obtain the stool sample.

A uterus that is enlarged, fixed, or irregular may have adhesions or contain a malignancy. Rectal masses are found in colorectal cancer.

Male Genitalia and Prostate

Examine the penis, retracting the foreskin, if present. Examine the scrotum, testes, and epididymis.

Findings include smegma, penile cancer, and scrotal hydroceles.

Proceed with the rectal examination. Assess rectal tone. Palpate for any rectal masses or nodularity or masses of the prostate. The anterior and central lobes of the prostate are inaccessible to palpation, which limits your ability to detect prostate enlargement or malignancy.

A loss of rectal tone can result in fecal incontinence. Rectal masses suggest colorectal cancer.

Rule out prostate cancer if nodules or masses are present. See Chapter 22, Anus, Rectum, and Prostate for discussion of prostate cancer screening on pp. 737–739.

Box 27-7. Timed Get Up and Go Test^{86,87}

Performed with patient wearing regular footwear, using usual assistive device if needed, and sitting back in an armless chair. After instructing the patient on what to do, on the word “Go,” the patient should:

1. Get up from the armless chair
2. Walk 3 m (in a line)
3. Turn around
4. Walk back to the chair
5. Sit back down

Time the second effort. Observe patient for postural stability, steppage, stride length, and sway.

Scoring:

- Normal: completes task in <10 seconds
- Abnormal: completes task in >20 seconds

Musculoskeletal System

Your evaluation of this system began with leg mobility testing during the 10-Minute Geriatric Screener (see Box 27-6, pp. 1142–1143) at the outset of the visit. Leg mobility is routinely tested by the “*Timed Get up and Go*,” or *TUG*, test for gait and balance, an excellent screen for risk of falling (Box 27-7).

See Chapter 23, Musculoskeletal System; see Table 23-1, pp. 824–825.

If the patient has joint deformities, deficits in mobility, pain with movement, or a delayed “get up and go” perform a more thorough examination of

individual joints and a more comprehensive neurologic examination.

Look for degenerative joint changes in osteoarthritis and joint inflammation from rheumatoid or gouty arthritis.

Low scores correlate with good functional independence; high scores correlate with poor functional independence and higher risk of falls.

Nervous System

As with the musculoskeletal examination, your evaluation began with the 10-Minute Geriatric Screener (see [Box 27-6](#)). Carefully assess memory and affect.

In [Chapter 9](#), Cognition, Behavior, and Mental Status, review how to distinguish delirium from depression and dementia: See [Table 9-3](#), Neurocognitive Disorders: Delirium and Dementia, p. 271, [Table 9-7](#), Screening for Dementia: The Mini-Cog, p. 276 and [Table 9-8](#), Screening for Dementia: Montreal Cognitive Assessment (MoCA), p. 277.

Pay close attention to gait and balance, particularly standing balance; timed 10-foot walk; stride characteristics like width, pace, and length of stride; and careful turning. When gait abnormalities are detected, pursue a more detailed neurologic examination.^{88,89}

Abnormalities of gait and balance, especially widening of base, slowing and lengthening of stride, and difficulty turning, are correlated with risk for falls.^{90,91}

Examine for evidence of *Tremor*, *Rigidity*, *Akinesia*, and *Postural instability*, or TRAP.

These are several of the most common features of Parkinson disease.⁹² The tremor in Parkinson disease is slow frequency, occurs at rest, has a “pill-rolling” quality, and is aggravated by stress and inhibited during sleep or movement.

Also look for bradykinesia, the most characteristic clinical sign, and micrographia, shuffling “freezing” gait, and difficulty rising from a chair.

RECORDING YOUR FINDINGS

Note that initially you may use sentences to describe your findings; later you will use phrases. The style below contains phrases appropriate for most write-ups. As you read through this physical examination, you will notice some atypical findings. Try to test yourself. See if you can interpret these findings in the context of all you have learned about the examination of the older adult.

Recording the Physical Examination of the Older Adult

Mr. J is an older adult who appears healthy but overweight, with good muscle bulk and tone. He is alert and interactive, with good recall of his life history. He is accompanied by his son.

Vital Signs: BP 145/88 mm Hg right arm, supine; 154/94 mm Hg left arm, supine. Heart rate (HR) 98 and regular. Respiratory rate (RR) 18/min. Temperature (oral) 98.6°F. Ht. (without shoes) 5' 10". Wt. (dressed) 195 lb, BMI 28.

10-Minute Geriatric Screener:

Vision: Patient reports difficulty reading. Visual acuity 20/60 on both eyes on Snellen chart.

Hearing: Cannot hear whispered voice in either ear. Cannot hear 1,000 or 2,000 Hz with audioscope in either ear.

Leg Mobility: Able to walk 10 ft briskly, turn, walk back to chair, and sit down in 9 seconds.

Urinary Incontinence: Has lost urine and gotten wet on 20 separate days.

Nutrition: Has lost 15 lb over the past 6 months without trying.

Memory: Can remember three items after 1 minute.

Depression: Does not often feel sad or depressed.

Physical Disability: Can walk fast but cannot ride a bicycle. Can do moderate but not heavy work around the house. Can go shopping for groceries or clothes. Can get to places out of walking distance. Can bathe each day without difficulty. Can dress, including buttoning and zipping, and can put on shoes.

Physical Examination:

Skin. Warm and moist. Nails without clubbing or cyanosis. Hair thinning at crown.

Head, Eyes, Ears, Nose, Throat (HEENT). Scalp without lesions. Skull NC/AT. Conjunctiva pink, sclera muddy. Pupils 2 mm constricting to 1 mm, round, regular, equally reactive to light and accommodation. Extraocular movements intact. Disc margins sharp, without hemorrhages or exudates. Mild arteriolar narrowing. TMs with good cone of light. Weber midline. AC \geq BC. Nasal mucosa pink. No sinus tenderness. Oral mucosa pink. Dentition fair. Caries present. Tongue midline, slight beefy redness. Pharynx without exudates.

Neck. Supple. Trachea midline. Thyroid lobes slightly enlarged, no nodules.

Lymph Nodes. No cervical, axillary, epitrochlear, or inguinal lymph nodes.

Thorax and Lungs. Thorax symmetric. Kyphosis noted. Lungs resonant with good excursion. Breath sounds vesicular. Diaphragms descend 4 cm bilaterally.

Cardiovascular. JVP 6 cm above the left atrium. Carotid upstrokes brisk, without bruits. PMI tapping, in the 5th ICS, 9 cm lateral to the midsternal line. II/VI harsh holosystolic murmur at the apex, radiating to the axilla. No other murmurs. No S₃, faint S₄ noted.

Abdomen. Flat, with active bowel sounds. Soft, nontender. No masses or hepatosplenomegaly. Liver span 7 cm in right

midclavicular line; edge smooth and palpable at the RCM. No CVAT.

Genitourinary. Circumcised male. No penile lesions. Testes descended bilaterally, smooth without masses or tenderness.

Rectal. Good rectal sphincter tone. Rectal vault without masses. Stool brown, negative for occult blood.

Extremities. Warm and without edema. Calves supple.

Peripheral Vascular. Pulses 2+ and symmetric.

Musculoskeletal. Mild degenerative changes at the knees, with quadriceps wasting. Creptitation felt in both knees. Good range of motion in all joints.

Neurologic. Oriented to person, place, and time. Montreal Cognitive Assessment (MoCA): score 29. Cranial nerves II–XII intact. Motor: Decreased quadriceps bulk. Tone intact. Strength 4/5 throughout. RAMs, finger-to-nose intact. Gait with widened base. Sensation intact to pinprick, light touch, position, and vibration. Romberg negative. Reflexes 2+ and symmetric, with plantar response downgoing.

Further evaluation for glasses and possibly a hearing aid is needed.

Further evaluation for incontinence, including “DIAPPERS” assessment (see p. 1142), prostate examination, and postvoid residual (requires bladder scan or catheterization) is needed.

Evaluate and monitor weight loss. Needs nutritional screen, p. 1142.

Consider an exercise regimen with strength training.

HEALTH PROMOTION AND COUNSELING: EVIDENCE AND RECOMMENDATIONS

Important Topics for Health Promotion and Counseling in the Older Adult

- When to screen
- Screening for visual and hearing impairments
- Exercise and physical activity
- Household safety and fall prevention
- Immunizations
- Cancer screening
- Detecting the “3 Ds”: delirium, dementia, and depression
- Elder mistreatment and abuse

When to Screen

As more adults live into their 80s and beyond, decisions about screening become more complex, and the evidence base for screening decisions becomes more limited.^{93,94} The aging population is physiologically heterogeneous, many with numerous chronic diseases and also many with delayed or absent disability. Moreover, level of function in “successful aging” does not always parallel the number of chronic ailments, and there are substantial regional gaps in availability and use of preventive services.⁹⁵ Although there is relative consensus about immunization recommendations and falls prevention, screening for specific diseases remains more controversial. **In general, individualized screening decisions should be based on each older adult’s health and functional status, including presence of comorbidity, rather than age alone.**^{96,97} This approach is depicted in **Figure 27-12**. The vertical axis shows the health status distribution of the population age 65 years and older, and the horizontal bars show the variation in importance of specific measures.

The American Geriatrics Society recommends a five-step approach to screening decisions:⁹⁸

1. Assess patient preferences
2. Interpret the available evidence

3. Estimate prognosis
4. Consider treatment feasibility
5. Optimize therapies and care plans

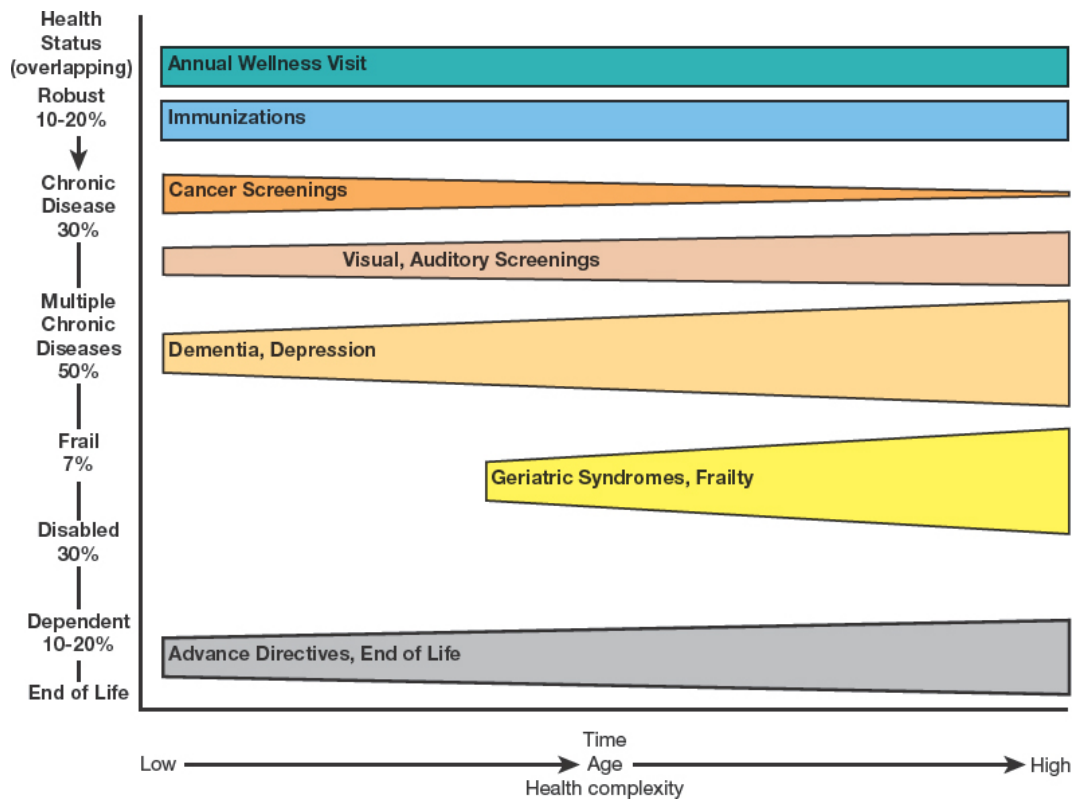

FIGURE 27-12. Older adults: relative role of screening and preventive services according to functional status.⁹⁴

If life expectancy is short, give priority to treatment that benefits the patient in the time that remains. Consider avoiding screening if it overburdens the older adults who have multiple clinical problems, shortened life expectancy, or dementia. Tests that help with prognosis and planning may still be warranted even if the patient does not want to pursue treatment.

Screening for Visual and Hearing Impairments

Among adults aged 65 to 69 years, 1% have visual impairment, increasing to 17% of those over age 80 years. About a third of adults over age 65 years have hearing loss, increasing to 80% in those over age 80 years. According to the U.S. Census Bureau's American Community Survey, a total of 7% of

adults aged 65 years and older reported having disability from visual impairment and 15% from hearing loss.⁹⁹

Although the U.S. Preventive Services Task Force (USPSTF) has cited insufficient evidence (I statement) to support screening for either hearing loss¹⁰⁰ or impaired visual acuity in older adults,¹⁰¹ geriatricians recommend screening for *vision* and *hearing* insofar as they are vital sensory modalities for daily living. They are key items in the *10-Minute Geriatric Screener*.

- Test vision objectively using an eye chart.
- Ask the patient whether they feel they have hearing impairment. If the patient says yes or gives an equivocal response, then they should be referred for audiometric testing. If the patient says no then proceed to the whisper test and more formal testing, if indicated.

See Chapter 12, Eyes, for screening older adults for impaired visual acuity, p. 380, and screening for glaucoma, p. 381.

See Chapter 13, Ears and Nose, for hearing loss screening in older adults, p. 407.

Exercise and Physical Activity

Exercise is one of the most effective ways to promote healthy aging. Abundant literature documents the many benefits of physical activity in older adults, even in those who are frail.^{93,102–105} These include a “decrease in all-cause mortality; reduced risk of functional limitation and role limitation, falls, hypertension, diabetes, colorectal cancer, and breast cancer; and improvement in cognitive function, physical function . . . quality of life . . . gait speed, balance, and performance of activities of daily living” as well as preservation of cognition.⁹³ Recommendations emphasize combining aerobic exercise with graded resistance training in major muscle groups to increase strength (Box 27-8). The many benefits of individualized supervised exercise plans usually outweigh the risks of joint pain, falls, and cardiac events.

See Chapter 6, Health Maintenance and Screening, Physical Activity and Exercise, pp. 172–174.

Box 27-8. CDC Exercise Recommendations for Older Adults¹⁰⁶

Adults need at least:

- 2 hours and 30 minutes (150 minutes) of moderate-intensity aerobic activity (i.e., brisk walking) every week **and**
- muscle-strengthening activities on two or more days a week that work all major muscle groups (legs, hips, back, abdomen, chest, shoulders, and arms)

OR

- 1 hour and 15 minutes (75 minutes) of vigorous-intensity aerobic activity (i.e., jogging or running) every week **and**
- muscle-strengthening activities on two or more days a week that work all major muscle groups (legs, hips, back, abdomen, chest, shoulders, and arms)

OR

- an equivalent mix of moderate- and vigorous-intensity aerobic activity **and**
- muscle-strengthening activities on two or more days a week that work all major muscle groups (legs, hips, back, abdomen, chest, shoulders, and arms)

Household Safety and Fall Prevention

Approximately 30% of adults aged 65 and older fall each year with a direct clinical cost of \$50 billion.¹⁰⁷ Many have hip fractures and traumatic brain injuries that impact daily function and independence. Emergency room visits and deaths are most likely to involve yard and garden equipment, ladders and stepstools, personal-use items like hair dryers and flammable clothing, and bathroom and sports injuries. Encourage older adults to adopt corrective measures for poor lighting, chairs at awkward heights, slippery or irregular surfaces, and environmental hazards (Box 27-9).

See Chapter 23, Musculoskeletal System for further discussion of multifactorial risk assessment and prevention of falls, p. 823.

Box 27-9. Household Safety Tips for Older Adults¹⁰⁸

- Install bright lighting and lightweight curtains or shades.
- Install handrails and lights on all staircases. Pathways and walkways should be well-lit.
- Remove items that cause tripping like papers, books, clothes, and shoes from stairs and walkways.
- Remove or secure small throw rugs and other rugs with double-sided tape.
- Wear shoes both inside and outside the house. Avoid bare feet and wearing slippers.
- Store medications safely.

- Keep commonly used items in cabinets that are easy to reach without using a step stool.
- Install grab bars and nonslip mats or safety strips in baths and showers.
- Repair faulty plugs and electrical cords.
- Install smoke alarms and have a plan for escaping fire.
- Secure all firearms.
- Have a clinical alert device/system for calling a universal emergency number such as 911 or emergency contacts.

Immunizations

A number of vaccines are routinely recommended for older adults in the United States (**Box 27-10**). For the most up-to-date recommendations, consult the annually updated guidelines and contraindications provided by the CDC at <http://www.cdc.gov/vaccines>.^{109,110}

See **Chapter 6, Health Maintenance and Screening, Immunization Guidelines for Adults**, pp. 183–188.

Box 27-10. Older Adult Immunizations, 2018¹¹¹

- *Influenza vaccination*: One high-dose vaccine annually
- Tetanus, diphtheria, and acellular pertussis (Tdap) vaccination: Administer 1 dose to older adults who previously did not receive a dose of tetanus toxoid, reduced diphtheria toxoid, and acellular pertussis vaccine (Tdap) as an adult or child
- *Tetanus and diphtheria toxoids (Td)*: One dose Td booster every 10 years
- *Varicella vaccination*: Administer 2 doses to older adults without evidence of immunity to varicella 4 to 8 weeks apart
- *Zoster vaccination*: Administer 2 doses of recombinant zoster vaccine (RZV) 2 to 6 months apart to adults ≥50 years regardless of past episodes of herpes zoster or receipt of zoster vaccine live (ZVL)
- *Pneumococcal vaccination*: Administer to immunocompetent older adults 1 dose of 13-valent pneumococcal conjugate vaccine (PCV13, Prevnar13) at age 65 years or older then followed by 1 dose of 23-valent pneumococcal polysaccharide vaccine (PPSV23, Pneumovax23) at least 1 year after PCV13. Once a dose of PPSV23 is given at age 65 years or older, no additional doses of PPSV23 should be administered.

Cancer Screening

Cancer screening recommendations for older adults remain controversial. In 2015, the American Geriatrics Society stated: “Don’t recommend screening for breast, colorectal, prostate or lung cancer without considering life expectancy and the risks of testing, overdiagnosis and overtreatment.”¹¹²

Individualized decision making based on the principles outlined in “When to Screen” discussed earlier should be advocated since “guidelines become less robust and evidence-based as individuals age and/or develop declining health status and disabilities.”⁹⁴

The recommendations of the USPSTF that target straightforward age cutoffs are summarized in [Box 27-11](#).

Box 27-11. Screening Recommendations for Older Adults: U.S. Preventive Services Task Force^{113–118}

- **Breast cancer (2016):** Recommends mammography every 2 years for women aged 50 to 74 years (grade B) and cites insufficient evidence for screening women aged ≥75 years (I statement).
- **Cervical cancer (2018):** Recommends *against* routine screening for women over age 65 years if they have had adequate recent screening with normal Pap smears and are not otherwise at high risk for cervical cancer, based on fair evidence (grade D).
- **Colorectal cancer (2016):** Recommends screening adults age 50 years through 75 years (grade A). The USPSTF in its new recommendation highlighted the evidence of reduction in mortality rather than emphasizing the specific screening approaches since no head-to-head studies exist demonstrating one strategy to be more effective than others. Available strategies and screening intervals include colonoscopy every 10 years, CT colonography every 5 years, annual fecal immunochemical test, annual high-sensitivity fecal occult blood test (FOBT), fecal DNA test every 1 or 3 years, or flexible sigmoidoscopy every 5 years. Recommends that routine screening for adults aged 76 to 85 years be individualized, considering the patient’s overall health and prior screening history due to moderate certainty that the net benefit is small (grade C).
- **Prostate cancer (2018):** Recommends that decisions about prostate-specific antigen testing for men aged 55 to 69 years be individualized, taking into account the patient’s values and preferences in the decision due to moderate certainty that the net benefit is small (grade C). Before deciding to screen, men should discuss the potential benefits and harms of screening with their clinician. Recommends *against* PSA-based screening for prostate cancer in men 70 years and older due to evidence that expected harms are greater than expected benefits.
- **Lung cancer (2013):** For adults aged 55 to 80 years with a 30 pack-year smoking history, and those who currently smoke or have quit within the past 15 years, recommends annual screening with low-dose computed tomography (grade B). Screening should be *discontinued* once a person has not smoked for 15 years or develops a health problem that substantially limits life expectancy or the ability to or willingness to undergo invasive diagnostic procedures or to have curative treatment.
- **Skin cancer (2016):** States that evidence is insufficient to balance the benefits and harms of whole-body skin examination by a clinician (I statement).

Recent more complex published frameworks include “weighing quantitative information, such as risk of cancer death and likelihood of beneficial and adverse screening outcomes, as well as qualitative factors, such as individual patients’ values and preferences.”¹¹⁹ The American College of Physicians has developed high- and low-value screening strategies that factor in health benefits, frequency of screening, and harms and costs (Box 27-12).¹²⁰

Box 27-12. Low-Value Screening for Five Types of Cancer in Adults >65 Years¹²⁰

Cancer Type	Screening Strategy	Low Value (not recommended)
Breast	Any screening	Older adult women ≥75 years or older adult women ≥65 years not in good health and with life expectancy <10 years
Cervical	Any screening	Older adult women >65 years with previous recent negative screening results
Colorectal	Any screening	Older adults >75 years or older adults ≥65 years not in good health and with life expectancy <10 years
	Colonoscopy	Older adults 65–74 years with normal colonic examination results (i.e. without adenomatous polyps) within the last 10 years or normal flexible sigmoidoscopy results within the last 5 years
Prostate	PSA testing	Older adult men 65–69 years who have not had an informed discussion and have not expressed a clear preference for testing after the discussion Older adult men >69 years or older adult men 65–69 years and not in good health and with a life expectancy <10 years

See further discussions about screening for skin cancer in Chapter 10, Skin, Hair, and Nails, pp. 302–303; breast cancer in Chapter 18, Breasts and Axillae, pp. 201–203; colorectal cancer in Chapter 19, Abdomen, pp. 652–653; cervical cancer in Chapter 21, Female Genitalia, p. 717; and prostate cancer in Chapter 22, Anus, Rectum, and Prostate, p. 737.

Detecting the “3 Ds”: Delirium, Dementia, and Depression

Delirium and dementia are increasingly common conditions in clinical practice and can present with subtle findings. Keep them in mind as you assess cognition and mental status. Differentiating depression, cognitive impairment, and altered consciousness can be challenging.

Delirium.

Delirium is an acute confusional state characterized by sudden onset, fluctuating course, inattention, and at times alteration of consciousness. Upon hospital admission, approximately 11% to 25% of older adult patients will have delirium and an additional 29% to 31% of older adult patients admitted without delirium will develop delirium.¹²¹ Risk for developing delirium depends on both predisposing conditions that increase susceptibility and the immediate precipitating factors. The Confusion Assessment Method (CAM) is recommended for screening at-risk patients. *It is important to note that cognitive impairment is the most consistently observed vulnerability factor for development of delirium.*

To address delirium in the clinical setting and to prevent untoward patient outcomes, the National Institutes of Health (NIH) has issued guidelines for preventing delirium that emphasize multicomponent interventions by interdisciplinary teams targeting key clinical precipitants.¹²²

See Chapter 9, Cognition, Behavior, and Mental Status for discussion of Confusion Assessment Method (CAM), pp. 266–267.

Dementia.

Dementia is characterized by declines in memory and cognitive ability that interfere with activities of daily living.¹²³ In the DSM-5, delirium and dementia fall under the new category of *neurocognitive disorders*. One of the aims of this reclassification is to reduce the stigma associated with dementia. The most common types are Alzheimer disease (affecting 5 million Americans over age 65 years), Lewy body dementia, and frontotemporal dementia.¹²³ Diagnosing dementia requires exclusion of delirium and depression. Teasing out age-related changes in cognition from *mild neurocognitive disorder* (also termed *mild cognitive impairment* or *prodromal dementia*) is also challenging. Less than 2% of patients with dementia have potentially reversible causes, such as hypothyroidism,

medication side effects, normal pressure hydrocephalus, or major depression.

A meta-analysis identified potentially modifiable risk factors for developing Alzheimer disease, including physical inactivity, depression, smoking, midlife hypertension, midlife obesity, cognitive inactivity or low educational attainment, and diabetes.¹²⁴ However, a 2011 NIH review concluded “currently, no evidence of even moderate scientific quality exists to support the association of any modifiable factors . . . with reduced risk for Alzheimer disease.”¹²⁵

See Chapter 9, Cognition, Behavior, and Mental Status, Spectrum of Cognitive Decline, p. 265.

See Table 9-4, Neurocognitive Disorders: Delirium and Dementia, p. 272, Table 9-7, Screening for Dementia: The Mini-Cog, p. 276, and Table 9-8, Screening for Dementia: The Montreal Cognitive Assessment (MoCA), p. 277.

Once you identify cognitive changes, a number of steps are helpful for planning patient care (Box 27-13).

See Chapter 2, Interviewing, Communication, and Interpersonal Skills, Patient with Altered Cognition, p. 62.

Box 27-13. Caring for Patients with Altered Cognition

- **Collateral information:** Obtain collateral information from family members and caretakers.
- **Neuropsychological testing:** Consider formal neuropsychological testing.
- **Contributing factors:** Investigate contributing factors such as medications; metabolic abnormalities; depression; delirium; substance abuse; and other clinical and psychiatric conditions, including vascular risk from diabetes and hypertension.
- **Caregivers:** Counsel families about the challenges for caregivers. The National Institute on Aging website: <https://www.nia.nih.gov/health/topics/caregiver-health/> is especially helpful about “Alzheimer caregiving.”¹²⁶ Review household safety measures.
- **Drivers with dementia:** Learn the laws about reporting *drivers with dementia* in your state. Consult the American Academy of Neurology evidence-based practice parameters for drivers with dementia, updated in 2010, and guidelines from numerous professional organizations, including the American Medical Association. Note, however, that underlying quantitative evidence linking assessment to road safety is limited.¹²⁷ A 2013 Cochrane review details the pitfalls of disqualifying impaired drivers, which can

lead to depression and social withdrawal if disqualification is premature.^{128,129} The review concludes that for drivers with dementia, there is no good evidence that neuropsychological or on-road assessment will maintain mobility and improve safety. The authors call for more research to develop assessment tools “that can reliably identify unsafe drivers with dementia in an office setting” and determine what changes in function provide a threshold for disqualification, as no single validated test is available.

- **Advance directives:** Encourage patient and family discussion of appointing a health care proxy and arranging for power of attorney, health care power of attorney, and advance directives while the patient can still contribute to active decision making.

Depression.

Depression affects 5% to 7% of community-dwelling older adults and approximately 10% of older men and 18% of older women, but is often undiagnosed, untreated, or undertreated.¹³⁰ Prevalence rises in those with multiple comorbidities and hospitalizations. Depressed men over age 65 years are at increased risk for suicide and require particularly careful evaluation. Effective treatment for older adults both reduces morbidity and extends life, and includes exercise, supportive and group therapy, and medication.¹³¹ Screening for the general adult population is recommended by the USPSTF (grade B)¹³² and should be implemented with adequate systems in place to ensure accurate diagnosis, effective treatment, and appropriate follow-up. Commonly used depression screening instruments include the Patient Health Questionnaire (PHQ) and the Geriatric Depression Scale in older adults.

See Chapter 9, Cognition, Behavior, and Mental Status, Screening for Depression, p. 263.

Elder Mistreatment and Abuse

Screen vulnerable older adults for possible *elder mistreatment*, which includes abuse, neglect, exploitation, and abandonment. Prevalence ranges from 5% to 10%, depending on the population studied, and is even higher among older adults with depression and dementia.^{133,134} Many cases are undetected due to the patient’s fear of reprisal, physical or cognitive inability to report abuse, and unwillingness to expose the abuser, of whom 90% are family members. **Self-neglect**, or “the behavior of an older adult person that threatens his/her own health and safety,” is also a growing national concern and represents more the 50% of adult protective service referrals.

In its 2018 review, the USPSTF found no valid, reliable screening tools in the primary care setting to identify abuse of older or vulnerable adults without recognized signs and symptoms of abuse and therefore cited insufficient evidence for recommending screening (I statement).¹³⁵ Consequently, a careful history and high index of suspicion are important.

Table 27-1. Selected Normal Anatomic and Physiologic Changes with Aging and Related Disease Outcomes ¹³⁵	
Normal Changes in Anatomy Clinical Manifestations and Disease Outcomes and Physiology	
Cardiovascular	
<ul style="list-style-type: none">■ Increase in thickness of left ventricular wall, involving both myocyte hypertrophy and increase in collagen deposition secondary to decreased turnover of these cells^{1,2}■ Myocardial thickening combined with lipofuscin deposits, fatty infiltration, and fibrosis²■ Dilation of left atrium³■ Loss of about 10% of pacemaker cells every decade⁴■ Increased fibrosis, myocyte hypertrophy, and calcium deposition⁵■ Increase in dilation, elasticity and rigidity of arterial walls, with decrease in sensitivity to receptor-mediated agents^{6–8}■ Increase in peripheral resistance and decrease in central arterial compliance^{6–8}	<ol style="list-style-type: none">1. Decrease in early diastolic cardiac filling, increase in cardiac filling pressure and lower threshold for dyspnea2. Left ventricular stiffness and thus a fourth heart sound3. Lone atrial fibrillation4. Sinus arrest or tachy–brady syndrome5. Prolonged PR and QRS intervals and right bundle branch block6. Atherosclerosis7. Systolic hypertension8. Stroke
Respiratory	
<ul style="list-style-type: none">■ Decrease in number and elasticity of parenchymal	<ol style="list-style-type: none">1. Gradual loss of elastic recoil of lungs

elastic fibers, the latter in part because of decrease in collagen levels^{1,2,4}

- Less effective ciliary action³
- Less compliant and stiffer chest wall³
- Weaker respiratory muscles and diaphragm, the latter by about 25%^{3,5,7}
- Decrease in forced expiratory volume and forced vital capacity (30% by age 80)^{6,7}
- Increase in residual volume by about 20 mL/year^{6,7}

2. Smaller airway size, with airway collapse in lower lung zone
3. Increase in susceptibility to respiratory infections
4. Decrease in both quiet breathing (effort-independent)
5. Decrease in forced breathing (effort-dependent)
6. Decrease in PaO_2 due to ventilation-perfusion mismatching (acceptable $\text{PaO}_2 = 100 - [0.32 \times \text{age}]$)
7. Decrease in pulmonary reserve and exercise tolerance

Gastrointestinal

- Increase in tongue varicosities¹
- Decrease in saliva production¹
- Increase in nonperistaltic spontaneous contractions of esophagus²
- Decrease in stomach acid production^{3,4}
- Decreased gastric acid clearance⁵
- Slowed gastric emptying after fatty meal, prolonging gastric distention⁶
- Decrease in gut-associated lymphoid tissue⁷
- Atrophy of large intestine mucosa⁸
- Decrease in tensile strength of colonic smooth muscle⁸
- Decrease in effectiveness of colonic contractions and sensitivity of rectal wall⁹
- Decrease in calcium absorption¹⁰
- Atheromata in large intestine vessels¹¹
- Decrease in liver size and blood flow¹²
- Decrease in pancreatic mass and enzyme reserves¹³

1. Increase in oral infections and gum disease
2. Dysphagia
3. Atrophic gastritis (in those >70 years, the incidence of atrophic gastritis is 16%)
4. Decrease in vitamin B₁₂ and iron absorption
5. Gastroesophageal reflux disease
6. Increasing meal-induced satiety
7. Impaired response to gastric mucosal injury, thus increasing risk of both gastric and duodenal ulcers
8. Increase in diverticulosis
9. Frequent constipation
10. Bone loss
11. Chronic intestinal ischemia
12. Impaired clearance of drugs requiring phase I metabolism
13. Decrease in insulin secretion and increase in insulin resistance

- Hyperplasia of pancreatic duct¹³
- Increase in pancreatic cyst formation, fatty deposition and deposition of lipofuscin granules in acinar cells¹³

Urinary

- Decrease in number and length of functional renal tubules¹
 - Increase in tubular diverticula and basement membrane thickness¹
 - Altered vascular pattern, atherosclerotic changes, altered arteriole-glomerular flow and focal ischemic lesions²
 - Decrease in creatinine clearance and glomerular filtration rate, the latter by about 10 mL/decade³
 - Decrease in concentrating and diluting capacity of kidneys⁴
 - Decrease in serum renin and aldosterone by about 30–50%⁴
 - Decrease in vitamin D activation⁵
1. Impairs permeability and decreased ability to resorb glucose
 2. Decreased renal blood flow with a selective loss of cortical vasculature
 3. Decrease in elimination of drugs and toxins (Given a decrease in renal drug elimination among older adult patients, clinicians must dose drugs for these patients with care. When hepatic clearance of drugs requiring phase I metabolism is also impaired, these drugs must be dosed with particular care)
 4. Fluid and electrolyte abnormalities causing increased volume depletion and dehydration, hyperkalemia and decrease in sodium and potassium excretion and conservation
 5. Vitamin D deficiency

Immunologic/Hematologic

- Average decline in function, including more stimulus and time required for activation¹
 - Decrease in T-cell function¹
 - Decrease in naive T cells and increase in memory T cells²
 - Gradual decrease in B-cell function³
 - Decrease in response of naive B cells to new antigens²
 - Atrophy of thymus^{4–6}
 - Loss of ability of hematopoietic stem cells to self-renew⁷
1. Less primary and secondary responses to infection
 2. Reduced body's ability to mount immune response to new pathogens
 3. Production of abnormal antibodies
 4. Decrease in production and functioning of T lymphocytes
 5. Decrease in proliferation of natural killer cells
 6. Decrease in production of cytokines needed for maturation of B cells
 7. Dysfunctional immune system
 8. Slight decrease in average values of both hemoglobin and hematocrit

- Decrease in rate of erythropoiesis and incorporation of iron into red blood cells⁸

Sensory Organs

Vision

- Loss of periorbital fat¹⁻³
- Laxity of eyelids¹⁻³
- Thickening and yellowing of lens combined with lipid infiltrate accumulations (arcus senilis)⁴
- Increase in fibrosis of iris⁵
- Increase in lens size and rigidity due to constant formation of central epithelial cells at front of lens⁶
- Progressive increase in annular layers of lens⁷
- Compression of central components that become hard and opaque⁷
- Decrease in lacrimation

Hearing

- Thickening of tympanic membrane and loss in its elasticity as well as in efficiency of its ossicular articulation⁹
- Decrease in the elasticity and efficiency of ossicular articulation¹⁰
- Increasing deficit in central processing^{11,12}

Smell and Thirst

- Decrease in smell detection by about 50%¹³
- Decrease in thirst drive¹⁴
- Impaired control of thirst by endorphins¹⁴

1. Sunken eyes
2. Senile entropion and ectropion
3. Increase in vulnerability to conjunctivitis
4. Decrease in transparency of cornea
5. Decreases accommodation and slows dark adaptation (as dark adaptation decreases with age, a person's continuing recognition of objects in subdued light requires double the illumination every 13 years)
6. Presbyopia
7. Increase in rate of cataract formation
8. Dry eye syndrome
9. Conductive deafness affecting low-frequency sounds
10. Sensorineural hearing loss of high-frequency sounds
11. Difficulty discriminating source of sound
12. Impaired discrimination of target from noise
13. Diminished ability to enjoy food and decrease in appetite
14. Dehydration

Dermatologic

- Decrease in skin elasticity¹
 - Decrease in barrier function²
 - Slower cell replacement³
1. Lax skin
 2. Dry skin
 3. Rough skin with delayed healing

- Ineffective DNA repair⁴
 - Altered mechanical protection and decrease in sensory perception⁵
 - Decrease in immunologic and inflammatory responses⁶
 - Decrease in sweating and effectiveness of thermoregulation⁷
 - Decrease in vitamin D production⁸
 - Loss of melanocytes at base of hair follicles⁹
 - Slowing of linear nail growth¹⁰
4. Increase in rate of photocarcinogenesis
 5. Greater susceptibility to injury
 6. Chronic low-grade infections and impaired wound healing, with persistent wounds and weak scars
 7. Tendency toward hyperthermia and greater vulnerability to both heat and cold
 8. Osteomalacia
 9. Gray hair
 10. Nails thicker, duller and more brittle, opaque and yellow, with development of longitudinal ridges

Nervous System

Central Nervous System^{1–3}

- Decrease in weight of brain and cerebral blood flow by about 20%^{1–3}
- Decrease in number and functioning of nerve cells^{1–3}
- Less fluid and stiffer cell membranes in brain neurons^{1–3}
- Irregularity in structure of internal membranes^{1–3}
- Accumulation of lipofuscin and tangled neurofibrils^{1–3}
- Decrease in ability of neuron to grow branches of both axons and dendrites⁴

Peripheral Nervous System

- Age-related changes in somatic motor function⁵
- Slower action potentials and spreading of muscle cell contraction^{6,7}
- Lower peak strength of muscle contractions, with slower relaxation⁷

1. After age 70, gradual decrease in vocabulary, with increase in semantic errors and abnormal prosody
2. Increased forgetfulness in noncritical areas, which does not affect function or impair recall of important memories
3. After age 80, slower central processing, which prolongs time to complete tasks
4. Decrease in fine motor control
5. Decrease in cells that can be stimulated and decrease in maximum strength of muscular contractions
6. Prolonged time required for impulses to arrive, muscle cells to contract and movements to be initiated
7. Decrease in maximal muscle strength when performing quick movements

Musculoskeletal

Muscle

- Decrease in muscle fibers (mainly type II—fast switch)¹

1. Decrease in muscle mass (sarcopenia), leading to lean body mass
2. Thin, bony appearance to hands

- Replacement of lost muscle tissue with tough fibrous tissue²

Bone

- Decrease in vitamin D absorption, which decreases osteoblasts³
- Decrease in bone formation and modeling by osteoblasts and osteoclasts, impairing bone microarchitecture³⁻⁶

Joints

- Decrease in thickness of articular cartilage, though not in nonarticular cartilage⁸
- Stiffer collagen, resulting in disordered cartilage matrix⁷

3. Brittle bone
4. Greater susceptibility to fracture, with slower healing
5. Osteoporosis
6. Dorsal kyphosis
7. Less ability to handle mechanical stresses
8. Joint breakdown, including inflammation, pain, stiffness, and deformity
9. Overall decrease and limitation in movement
10. Decrease in arm swing and steadiness of walking

Endocrine

Pituitary gland

- Minimal changes but on average, decrease in pulsatile secretion pattern, including nocturnal pulsatile secretion of prolactin^{1,2}

Pineal gland

- Decrease in diurnal melatonin rhythm^{3,4}

Thyroid gland

- Atrophy, with increased fibrosis and nodule formation⁵
- Decrease in T4 production in the very old (if aging is normal, blood thyroxine concentration continues unchanged even though T4 production decreases)⁵

Parathyroid glands

- In women over 40 years of age, increase in parathyroid hormone and decrease in metabolism, with associated decrease in 1,25 (OH) vitamin D levels and changes in bone mineral homeostasis⁶

1. Decrease in size of various structures
2. Decrease in lean body mass to fat ratio
3. Insomnia
4. Deficit in free-radical defenses
5. Increase in rate of hypo- and hyperthyroidism
6. Vitamin D deficiency
7. Orthostatic hypotension
8. Masculinization of postmenopausal women
9. Decrease in immune function increasing the risk of infection and cancer
10. Changes in skin, hair, muscle and bone and decrease in body fat, despite increase in leptin
11. Skin changes, increase in LDL and decrease in bone minerals
12. Decrease in body fat

Adrenal gland

- Moderate decrease in aldosterone secretion⁷
- In postmenopausal women, increase in androgen secretion⁸

Thymus

- Decrease in immune function⁹

Male gonads

- Large decrease in estrogen and progesterone¹¹
- After age 70, decrease in leptin¹²

Table 27-2. Interviewing Older Adults: Enhancing Culturally Appropriate Care^{136, 137}

Cultural Dimension	Interview
Cultural Identity of the Individual	Where are you and your family from? What is your ancestry? Are there cultural differences between you and your parents or you and your significant other? Do you feel a strong connection to any groups of people? If so, whom? What foods do you eat? What holidays do you celebrate? What languages do you speak? With whom do you speak these languages? What languages would you like to speak with me? What types of activities do you enjoy? What are your sources for news and entertainment? Has this changed over time?
Cultural Explanations of the Individual's Illness	Do you or anyone else have a name for the problem you're having now? Why do you think it's happening to you?

	<p>What will make it better or worse?</p> <p>When did it start and when do you think you'll get better?</p> <p>Has anyone else you know had this problem?</p> <p>What activities has this problem stopped you from doing that you, your family, or your friends expect?</p> <p>Who else have you seen for help with this problem?</p> <p>Should I talk to anyone else you trust to help you with this problem?</p>
<p>Cultural Factors Related to Psychological Environment and Levels of Functioning</p>	<p>Who lives at home with you?</p> <p>Can they help with this problem?</p> <p>Who else can help you?</p> <p>Is anything going on to make this problem better or worse?</p> <p>How has this problem affected your life?</p> <p>Is it preventing you from working?</p> <p>Moving, grooming, feeding, or sleeping?</p> <p>Do people close to you understand how you feel?</p>
<p>Cultural Elements of the Clinician–Patient Relationship</p>	<p>Do you think your friends or family would be upset if you spoke to me about the problem?</p> <p>What can I do to make you feel more comfortable?</p> <p>How often can you see me?</p> <p>Do you have any wishes for or concerns about treatment?</p> <p>What are your thoughts about medications?</p> <p>Can I share your answers with anyone else you trust?</p>

REFERENCES

1. World Health Organization. *World report on ageing and health*. Geneva, Switzerland; 2015. Available at www.who.org. Accessed November 10, 2018.
2. Older Americans 2016: Key Indicators of Well-Being. Available at <https://agingstats.gov/docs/LatestReport/Older-Americans-2016-Key-Indicators-of-WellBeing.pdf>.

Accessed November 9, 2018.

3. Centers for Disease Control and Prevention, U.S. Department of Health and Human Services. Health, United States, 2013. DHHS Publication No. 2014–1232, 2013. Available at <http://www.cdc.gov/nchs/data/abus/abus13.pdf#018>. Accessed November 10, 2018.
4. Sabia S, Singh-Manoux A, Hagger-Johnson G, et al. Influence of individual and combined healthy behaviours on successful aging. *CMAJ*. 2012;184:1985–1992.
5. Davy C, Bleasel J, Liu H, et al. Effectiveness of chronic care models: opportunities for improving healthcare practice and health outcomes: a systematic review. *BMC Health Serv Res*. 2015;15:194.
6. Partnership for Health in Aging Workgroup on Interdisciplinary Team Training in Geriatrics. Position statement on interdisciplinary team training in geriatrics: an essential component of quality health care for older adults. *J Am Geriatr Soc*. 2014;62:961–965.
7. Bodenheimer T, Wagner EH, Grumbach K. Improving primary care for patients with chronic illness. *JAMA*. 2002;288:1775–1779.
8. Institute of Medicine. *Crossing The Quality Chasm: A New Health System For The 21st Century*. Washington, DC: National Academy Press; 2011.
9. Reuben DB, Tinetti ME. Goal-oriented patient care—an alternative health outcome paradigm. *N Engl J Med*. 2012;366:777–779.
10. Quinlan N, O’Neill D. “Older” or “elderly”—are medical journals sensitive to the wishes of older people? *J Am Geriatr Soc*. 2008;56(10):1983–1984.
11. Cozma, Raluca. Media Takes: on Aging. International Longevity Center—USA. 2009. Available at http://www.ilc-alliance.org/images/uploads/publication-pdfs/Media_Takes_On_Aging.pdf. Accessed November 10, 2018.
12. Carlson C, Merel SE, Yukawa M. Geriatric syndromes and geriatric assessment for the generalist. *Med Clin North Am*. 2015;99:263–279.
13. Frontera WR. Physiologic changes of the musculoskeletal system with aging: a brief review. *Phys Med Rehabil Clin N Am*. 2017;28(4):705–711.
14. Smith WCS. Hypertension in the elderly: an opportunity to improve health. *Proc R Coll Physicians Edinb*. 1999;29:211–213.
15. Kane EL, Ouslander JG, Abrass IB, et al. [Chapter 3](#): Evaluating the geriatric patient. In: *Essentials of Clinical Geriatrics*. 7th ed. New York: McGraw-Hill Medical; 2013.
16. Morley JE, Tolsen DT. [Chapter 3](#): The physiology of aging. In: Vellas BJ, Pathy MS, Sinclair A, et al., eds. *Pathy’s Principles and Practice of Geriatric Medicine*. 5th ed. Oxford: John Wiley & Sons, Inc.; 2012:33.
17. Otto CM, Lind BK, Kitzman DW, et al. Association of aortic-valve sclerosis with cardiovascular mortality and morbidity in the elderly. *N Engl J Med*. 1999;341(3):142–147.
18. Morley JE, Tolsen DT. [Chapter 9](#): Sexuality and aging. In: Vellas BJ, Pathy MS, Sinclair A, et al., eds. *Pathy’s Principles and Practice of Geriatric Medicine*. 5th ed. Oxford: John Wiley & Sons, Inc.; 2012:93.
19. Gorina Y, Schappert S, Bercovitz A, et al. Prevalence of incontinence among older Americans. National Center for Health Statistics. *Vital Health Stat*. 2014;(36):1–33. Available at http://www.cdc.gov/nchs/data/series/sr_03/sr03_036.pdf. Accessed November 10, 2018.
20. Hollingsworth JM, Wilt TJ. Lower urinary tract symptoms in men. *BMJ*. 2014;349:g4474.

21. Evans WJ. Sarcopenia should reflect the contribution of age-associated changes in skeletal muscle to risk of morbidity and mortality in elderly people. *J Am Med Dir Assoc*. 2015;16:546–547.
22. Demonet JF, Celsis P. [Chapter 5](#): Aging of the brain. In: Vellas BJ, ed. *Pathy's Principles and Practice of Geriatric Medicine*. 5th ed. John Wiley & Sons, Inc.; 2012:49.
23. O'Keefe J. Creating a Senior Friendly Physical Environment in our Hospitals. The Regional Geriatric Assessment Program of Ottawa. Available at <http://www.rgpeo.com>. Accessed October 28, 2018.
24. Rosen SL, Reuben DB. Geriatric assessment tools. *Mt Sinai J Med*. 2011;78:489–497.
25. Bhatia LC, Naik RH. Clinical profile of acute myocardial infarction in elderly patients. *Cardiovasc Dis Res*. 2013;4:107–111.
26. Papaleontiou M, Haymart MR. Approach to and treatment of thyroid disorders in the elderly. *Med Clin North Am*. 2012;96:297–310.
27. Koroukian SM, Warner DF, Owusu C, et al. Multimorbidity redefined: prospective health outcomes and the cumulative effect of co-occurring conditions. *Prev Chronic Dis*. 2015;12:E55.
28. Strandberg TE, Pitkälä KH, Tilvis RS, et al. Geriatric syndromes—vascular disorders? *Ann Med*. 2013;45:265–273.
29. Yeo G. How will the U.S. healthcare system meet the challenge of the ethnogeriatric imperative? *J Am Geriatr Soc*. 2009;57:1278–1285.
30. Jackson CS, Gracia JN. Addressing health and health-care disparities: the role of a diverse workforce and the social determinants of health. *Public Health Rep*. 2014;129:57–61.
31. Ng JH, Bierman AS, Elliott MN, et al. Beyond black and white: race/ethnicity and health status among older adults. *Am J Manag Care*. 2014;20:239–248.
32. Centers for Disease Control and Prevention, U.S. Department of Health and Human Services. Percent of U.S. adults 55 and over with chronic conditions. 2009. Available at http://www.cdc.gov/nchs/health_policy/adult_chronic_conditions.htm. Accessed November 8, 2018.
33. Wooten JM. Rules for improving pharmacotherapy in older adult patients: part 1 (rules 1–5). *South Med J*. 2015;108:97–104.
34. Wooten JM. Rules for improving pharmacotherapy in older adult patients: part 2 (rules 6–10). *South Med J*. 2015;108:145–150.
35. American Geriatrics Society 2015 Beers Criteria Update Expert Panel. American Geriatrics Society 2015 updated beers criteria for potentially inappropriate medication use in older adults. *J Am Geriatr Soc*. 2015;63(11):2227–2246.
36. By the 2019 American Geriatrics Society Beers Criteria® Update Expert Panel. American Geriatrics Society 2019 Updated AGS Beers Criteria® for Potentially Inappropriate Medication Use in Older Adults. *J Am Geriatr Soc*. 2019;67(4):674–694.
37. Redmond P, Grimes TC, McDonnell R, et al. Impact of medication reconciliation for improving transitions of care. *Cochrane Database Syst Rev*. 2018;8:CD010791.
38. Wang YP, Andrade LH. Epidemiology of alcohol and drug use in the elderly. *Curr Opin Psychiatry*. 2013;26:343–348.
39. Centers for Disease Control and Prevention. Cigarette Smoking—United States, 2006–2008 and 2009–2010, Table 1. Prevalence of current smoking among persons aged 12–17 years, by selected

characteristics—National Survey on Drug Use and Health, United States, 2006–2010, in CDC Health Disparities and Inequalities Report—United States, 2013. *MMWR Suppl.* 62(3):82. Available at <http://www.cdc.gov/mmwr/pdf/other/su6203.pdf>. Accessed October 28, 2018.

40. National Institute on Aging. Older Adults and Alcohol. Available at <https://order.nia.nih.gov/sites/default/files/2018-01/older-adults-and-alcohol.pdf>. Accessed October 28, 2018.
41. Esser MB, Hedden SL, Kanny D, et al. Prevalence of alcohol dependence among US adult drinkers, 2009–2011. *Prev Chronic Dis.* 2014;11:E206.
42. American Geriatrics Society. Alcohol use disorders in older adults. AGS clinical practice guidelines screening recommendation. *Ann Long Term Care.* 2006;14. Available at <http://www.annalsoflongtermcare.com/article/5143>. Accessed November 10, 2018.
43. Wilson SR, Knowles SB, Huang Q, et al. The prevalence of harmful and hazardous alcohol consumption in older U.S. adults: data from the 2005–2008 National Health and Nutrition Examination Survey (NHANES). *J Gen Intern Med.* 2014;29:312–319.
44. Bommersbach TJ, Lapid MI, Rummans TA, et al. Geriatric alcohol use disorder: a review for primary care physicians. *Mayo Clin Proc.* 2015;90:659–666.
45. Morley JE. Undernutrition in older adults. *Fam Pract.* 2012;29(Suppl 1):i89–i93.
46. National Center for Chronic Disease Prevention and Health Promotion. *Centers for Disease Control and Prevention. Table 1, The national report card on healthy aging. How healthy are older adults in the United States.* Atlanta: Centers for Disease Control and Prevention, U.S. Department of Health and Human Services; 2013: 15. Available at <http://www.cdc.gov/aging/pdf/state-aging-health-in-america-2013.pdf>. Accessed November 10, 2018.
47. Collard RM, Boter H, Schoevers RA, et al. Prevalence of frailty in community-dwelling older persons: a systematic review. *J Am Geriatr Soc.* 2012;60:1487–1492.
48. Song X, Mitnitski A, Rockwood K. Prevalence and 10-year outcomes of frailty in older adults in relation to deficit accumulation. *J Am Geriatr Soc.* 2010;58:681–687.
49. Clegg A, Rogers L, Young J. Diagnostic test accuracy of simple instruments for identifying frailty in community-dwelling older people: a systematic review. *Age Ageing.* 2015;44:148–152.
50. O’Sullivan R, Mailo K, Angeles R, et al. Advance directives: survey of primary care patients. *Can Fam Physician.* 2015;61:353–356.
51. Torke AM, Sachs GA, Helft PR, et al. Scope and outcomes of surrogate decision making among hospitalized older adults. *JAMA Intern Med.* 2014;174:370–377.
52. Billings JA. The need for safeguards in advance care planning. *J Gen Intern Med.* 2012;27:595–600.
53. Swetz KM, Kamal AH. In the clinic. Palliative care. *Ann Intern Med.* 2012;156:ITC2–1.
54. Moore AA, Siu AL. Screening for common problems in ambulatory elderly: clinical confirmation of a screening instrument. *Am J Med.* 1996;100:438–443.
55. Resnick NM, Yalla SV. Management of urinary incontinence in the elderly. *NEJM.* 1985;313:800–805.
56. Abrams P, Andersson KE, Apostolidis A, et al. 6th International Consultation on Incontinence. Recommendations of the International Scientific Committee: Evaluation and Treatment of Urinary

Incontinence, Pelvic Organ Prolapse and Faecal Incontinence. *Neurourol Urodyn*. 2018;37(7):2271–2272.

57. Gillespie LD, Robertson MC, Gillespie WJ, et al. Interventions for preventing falls in older people living in the community. *Cochrane Database Syst Rev*. 2012;9:CD007146.
58. James PA, Oparil S, Carter BL, et al. 2014 Evidence-based guidelines for the management of high blood pressure in adults: report from the panel members appointed to the eighth joint national committee (JNC8). *JAMA*. 2014;311:507–520.
59. Krakoff LR, Gillespie RL, Ferdinand KC, et al. 2014 hypertension recommendations from the eighth joint national committee panel members raise concerns for elderly black and female populations. *J Am Coll Cardiol*. 2014;64:394–402.
60. Benetos A, Rossignol P, Cherubini A, et al. Polypharmacy in the aging patient: management of hypertension in octogenarians. *JAMA*. 2015;314:170–180.
61. Bangalore S, Gong Y, Cooper-DeHoff RM, et al. 2014 Eighth Joint National Committee panel recommendation for blood pressure targets revisited: results from the INVEST study. *J Am Coll Cardiol*. 2014;64:784–793.
62. Weber MA, Bakris GL, Hester A, et al. Systolic blood pressure and cardiovascular outcomes during treatment of hypertension. *Am J Med*. 2013;126:501–508.
63. Kitzman DW, Taffet G, Kitzman DW, et al. Chapter 74: Effects of aging on cardiovascular structure and function. In: Halter JB, Ouslander JG, Tinetti ME, et al., eds. *Hazzard's Geriatric Medicine and Gerontology*. 6th ed. New York: McGraw-Hill; 2009.
64. Freeman R, Wieling W, Axelrod FB, et al. Consensus statement on the definition of orthostatic hypotension, neurally mediated syncope and the postural tachycardia syndrome. *Clin Auton Res*. 2011;21:69–72.
65. Vijayan J, Sharma VK. Neurogenic orthostatic hypotension—management update and role of droxidopa. *Ther Clin Risk Manag*. 2015;8:915–923.
66. Sathiyapalan T, Aye MM, Atkin SL. Postural hypotension. *BMJ*. 2011;342:d3128.
67. Lal H, Cunningham AL, Godeaux O, et al. Efficacy of an adjuvant herpes zoster subunit vaccine in older adults. *N Engl J Med*. 2015;372:2087–2096.
68. Wilson JF. In the clinic. Herpes zoster. *Ann Intern Med*. 2011;154:ITC31–15; quiz ITC316.
69. Perlmuter LC, Sarda G, Casavant V, et al. A review of the etiology, associated comorbidities, and treatment of orthostatic hypotension. *Am J Ther*. 2013;20:279–291.
70. National Eye Institute. Eyelid Disorders-Entropion and Ectropion. Available at <https://nei.nih.gov/faqs/eyelid-disorders-entropion-and-ectropion>. Accessed November 8, 2018.
71. Addis VM, DeVore HK, Summerfield ME. Acute visual changes in the elderly. *Clin Geriatr Med*. 2013;29:165–180.
72. Borooah S, Dhillon A, Dhillon B. Gradual loss of vision in adults. *BMJ*. 2015;350:h2093.
73. Liew G, Baker ML, Wong TY, et al. Differing associations of white matter lesions and lacunar infarction with retinal microvascular signs. *Int J Stroke*. 2014;9:921–925.
74. Wang JJ, Baker ML, Hand PJ, et al. Transient ischemic attack and acute ischemic stroke: associations with retinal microvascular signs. *Stroke*. 2011;42:404–408.

75. Vajaranant TS, Wu S, Torres M, et al. The changing face of primary open-angle glaucoma in the United States: demographic and geographic changes from 2011 to 2050. *Am J Ophthalmol*. 2012;154:303–314.e3.
76. Ratnapriya R, Chew EY. Age-related macular degeneration—clinical review and genetics update. *Clin Genet*. 2013;84:160–166.
77. Bagai A, Thavendiranathan P, Detsky AS. Does this patient have hearing impairment? *JAMA*. 2006;295:416–428.
78. Friedman PK, Kaufman LB, Karpas SL. Oral health disparity in older adults: dental decay and tooth loss. *Dent Clin North Am*. 2014;58:757–770.
79. Yellowitz JA, Schneiderman MT. Elder’s oral health crisis. *J Evid Based Dent Pract*. 2014;14(Suppl):191–200.
80. Gibson PG, McDonald VM, Marks GB. Asthma in older adults. *Lancet*. 2010;376:803–813.
81. Coffey S, Cox B, Williams MJ. The prevalence, incidence, progression, and risks of aortic valve sclerosis: a systematic review and meta-analysis. *J Am Coll Cardiol*. 2014;63:2852–2861.
82. Manning MJ. Asymptomatic aortic stenosis in the elderly: a clinical review. *JAMA*. 2013;310:1490–1497.
83. McDermott MM. Lower extremity manifestations of peripheral artery disease: the pathophysiologic and functional implications of leg ischemia. *Circ Res*. 2015;116:1540–1550.
84. Miller KL, Baraldi CA. Geriatric gynecology: promoting health and avoiding harm. *Am J Obstet Gynecol*. 2012;207:355–367.
85. Zendell K, Edwards L. Lichen sclerosus with vaginal involvement: report of 2 cases and review of the literature. *JAMA Dermatol*. 2013;149:1199–1202.
86. Mathias S, Nayak USL, Isaacs B. Balance in elderly patient: the “get up and go” test. *Arch Phys Med Rehabil*. 1986;67:387–389.
87. Podsiadlo D, Richardson S. The timed “up and go”: a test of basic functional mobility for frail elderly persons. *J Am Geriatr Soc*. 1991;39:142–148.
88. Jankovic J. Gait disorders. *Neurol Clin*. 2015;33:249–268.
89. Lam R. Office management of gait disorders in the elderly. *Can Fam Physician*. 2011;57:765–770.
90. Panel on Prevention of Falls in Older Persons, American Geriatrics Society and British Geriatrics Society. Summary of the updated American Geriatrics Society/British Geriatrics Society clinical practice guideline for prevention of falls in older persons, 2010. *J Am Geriatr Soc*. 2011;59:148–157.
91. Moyer VA; U.S. Preventive Services Task Force. Prevention of falls in community-dwelling older adults: U.S. Preventive Services Task Force recommendation statement. *Ann Intern Med*. 2012;157:197–204.
92. Frank C, Pari G, Rossiter JP. Approach to diagnosis of Parkinson disease. *Can Fam Physician*. 2006;52:862–868.
93. Gestuvo MK. Health maintenance in older adults: combining evidence and individual preferences. *Mt Sinai J Med*. 2012;79:560–578.
94. Nicholas JA, Hall WJ. Screening and preventive services for older adults. *Mt Sinai J Med*. 2011;78:498–508.

95. Centers for Disease Control and Prevention. *Administration on Aging, Agency for Healthcare Research and Quality, Centers for Medicare and Medicaid Services. Enhancing Use of Clinical Preventive Services Among Older Adults*. Washington, DC: AARP; 2011. Available at http://www.cdc.gov/aging/pdf/Clinical_Preventive_Services_Closing_the_Gap_Report.pdf. Accessed November 10, 2018.
96. Eckstrom K, Feeny DH, Walter LC, et al. Individualizing cancer screening in older adults: a narrative review and framework for future research. *J Gen Intern Med*. 2013;28:292–298.
97. Leipzig RM, Whitlock EP, Wolff TA, et al. Reconsidering the approach to prevention recommendations for older adults. *Ann Intern Med*. 2010;153:809–814.
98. American Geriatrics Society Expert Panel on the Care of Older Adults with Multimorbidity. Patient-centered care for older adults with multiple chronic conditions: a stepwise approach from the American Geriatrics Society: American Geriatrics Society Expert Panel on the Care of Older Adults with Multimorbidity. *J Am Geriatr Soc*. 2012;60:1957–1968.
99. Administration on Aging. A profile of older Americans: 2017. Available at <https://acl.gov/sites/default/files/Aging%20and%20Disability%20in%20America/2017OlderAmericansProfile.pdf>. Accessed November 10, 2018.
100. Moyer VA; U.S. Preventive Services Task Force. Screening for hearing loss in older adults: U.S. Preventive Services Task Force recommendation statement. *Ann Intern Med*. 2012;157:655–661.
101. U.S. Preventive Services Task Force. Draft Recommendation Statement Impaired Visual Acuity in Older Adults: Screening. 2015. Available at <http://www.uspreventiveservicestaskforce.org/Page/Document/draft-recommendation-statement161/impaired-visual-acuity-in-older-adults-screening>. Accessed November 10, 2018.
102. Hötting K, Röder B. Beneficial effects of physical exercise on neuroplasticity and cognition. *Neurosci Biobehav Rev*. 2013;37(9 Pt B):2243–2257.
103. Buchman AS, Boyle PA, Yu L, et al. Total daily physical activity and the risk of AD and cognitive decline in older adults. *Neurology*. 2012;78:1323–1329.
104. Lee L, Heckman G, Mohar FJ. Frailty: Identifying elderly patients at high risk of poor outcomes. *Can Fam Physician*. 2015;61:227–231.
105. Chou CH, Hwang CL, Wu YT. Effect of exercise on physical function, daily living activities, and quality of life in the frail older adults: a meta-analysis. *Arch Phys Med Rehabil*. 2012;93:237–244.
106. Centers for Disease Control and Prevention. How much physical activity do older adults need? Physical activity is essential to healthy aging. Updated June 4, 2015. Available at http://www.cdc.gov/physicalactivity/basics/older_adults/index.htm. Accessed November 10, 2018.
107. Bergen G, Stevens M., Burns E. Falls and fall injuries among adults aged ≥ 65 years—United States, 2014. *MMWR Morb Mortal Wkly Rep*. 2016;65:993–998.
108. Health in Aging. Home Safety Tips for Older Adults: Tools and Tips. Updated September 23, 2013. Available at <http://www.healthinaging.org/resources/resource:home-safety-tips-for-older-adults/>. Accessed November 8, 2018.
109. Centers for Disease Control and Prevention. Vaccine information statements. Available at <http://www.cdc.gov/vaccines/hcp/vis/>. Accessed November 10, 2018.
110. Kim DK, Bridges CB, Harriman KH. Advisory Committee on Immunization Practices recommended immunization schedule for adults aged 19 years or older: United States, 2015. *Ann Intern Med*. 2015;162:214.

111. Advisory Committee on Immunization Practices (ACIP). Recommended Immunization Schedule for Adults Aged 19 Years or Older, United States 2018. Available at <https://www.cdc.gov/vaccines/schedules/hcp/adult.html>. Accessed November 10, 2018.
112. American Geriatrics Society. Ten things physicians and patients should question—Choosing wisely, American Board of Internal Medicine, 2015. Available at <http://www.choosingwisely.org/societies/american-geriatrics-society/>. Accessed October 28, 2018.
113. U.S. Preventive Services Task Force. Recommendations for Breast Cancer: Screening. Available at <https://www.uspreventiveservicestaskforce.org/Page/Document/RecommendationStatementFinal/breast-cancer-screening1>. Accessed November 10, 2018.
114. U.S. Preventive Services Task Force. Recommendations for Cervical Cancer: Screening. Available at <https://www.uspreventiveservicestaskforce.org/Page/Document/UpdateSummaryFinal/cervical-cancer-screening2>. Accessed November 10, 2018.
115. U.S. Preventive Services Task Force. Recommendations for Colorectal Cancer: Screening. Available at <https://www.uspreventiveservicestaskforce.org/Page/Document/UpdateSummaryFinal/colorectal-cancer-screening2>. Accessed November 10, 2018.
116. U.S. Preventive Services Task Force. Recommendations for Prostate Cancer: Screening. Available at <https://www.uspreventiveservicestaskforce.org/Page/Document/UpdateSummaryFinal/prostate-cancer-screening1>. Accessed November 10, 2018.
117. U.S. Preventive Services Task Force. Recommendations for Lung Cancer: Screening. Available at <https://www.uspreventiveservicestaskforce.org/Page/Document/UpdateSummaryFinal/lung-cancer-screening>. Accessed November 10, 2018.
118. U.S. Preventive Services Task Force. Recommendations for Skin Cancer: Screening. Available at <https://www.uspreventiveservicestaskforce.org/Page/Document/UpdateSummaryFinal/skin-cancer-screening2>. Accessed November 10, 2018.
119. Walter LC, Covinsky KE. Cancer screening in elderly patients—a framework for individualized decision making. *JAMA*. 2011;285:2750–2756.
120. Wilt TJ, Harris RP, Qaseem A. Screening for cancer: advice for high value care from the American college of physicians. *Ann Intern Med*. 2015;162:718–725.
121. Vasilevskis EE, Han JH, Hughes CG, et al. “Epidemiology and risk factors for delirium across hospital settings” Best practice & research. *Clinical Anaesthesiology*. 2012; 26(3):277–287.
122. O’Mahony R, Murthy L, Akunne A, et al.; Guideline Development Group. Synopsis of the National Institute for Health and Clinical Excellence guideline for prevention of delirium. *Ann Intern Med*. 2011;154:746–751.
123. Centers for Disease Control and Prevention. What is dementia? Available at <https://www.cdc.gov/aging/dementia/>. Accessed January 23, 2020.
124. Barnes DE, Yaffe K. The projected effect of risk factor reduction on Alzheimer’s disease prevalence. *Lancet Neurol*. 2011;10:819–828.
125. Daviglus ML, Bell CC, Berrettini W, et al. National Institutes of Health State-of-the-Science Conference statement: preventing Alzheimer disease and cognitive decline. *Ann Intern Med*. 2010;153:176–181.
126. National Institute on Aging. Alzheimer’s Caregiving. Available at <https://www.nia.nih.gov/health/alzheimers/caregiving>. Accessed on November 8, 2018.

127. Rizzo M. Impaired driving from medical conditions: a 70-year-old man trying to decide if he should continue driving. *JAMA*. 2011;305:1018–1026.
128. Iverson DJ, Gronseth GS, Reger MA, et al. Practice Parameter update: evaluation and management of driving risk in dementia. Report of the Quality Standards Subcommittee of the American Academy of Neurology. *Neurology*. 2010;74:1316–1324.
129. Martin AJ, Marottoli R, O'Neill D. Driving assessment for maintaining mobility and safety in drivers with dementia. *Cochrane Database Syst Rev*. 2013;8:CD006222.
130. Park M, Unützer J. Geriatric depression in primary care. *Psych Clin North Am*. 2011;34:469–487, ix–x.
131. Arean PA, Niu G. Choosing treatment for depression in older adults and evaluating response. *Clin Geriatr Med*. 2014;30:535–551.
132. Siu AL, Bibbins-Domingo K, Grossman DC, et al; U.S. Preventive Services Task Force (USPSTF). Screening for depression in adults US Preventive Services Task Force recommendation statement. *JAMA*. 2016;315(4):380–387.
133. Wang XM, Brisbin S, Loo T, et al. Elder abuse: an approach to identification, assessment and intervention. *CMAJ*. 2015;187:575–581.
134. Acierno R, Hernandez MA, Amstadter AB, et al. Prevalence and correlates of emotional, physical, sexual, and financial abuse and potential neglect in the United States: The National Elder Mistreatment Study. *Am J Public Health*. 2010;100:292–297.
135. U.S. Preventive Services Task Force, Curry SJ, Krist AH, et al. Screening for intimate partner violence, elder abuse, and abuse of vulnerable adults US Preventive Services Task Force final recommendation statement. *JAMA*. 2018;320(16):1678–1687.
136. Rughwani N. Normal anatomic and physiologic changes with aging and related disease outcomes: a refresher. *Mt Sinai J Med*. 2011;78(4):509–514.
137. Aggarwal NK. Reassessing cultural evaluations in geriatrics: insights from cultural psychiatry. *J Am Geriatr Soc*. 2010;58(11):2191–2196.

Index

Note: Page numbers followed by f indicate figures; those followed by b indicate in-chapter boxed material; those followed by t indicate end-of-chapter tables.

A

- ABCDE-EFG method, for melanoma, 286, 286f, 296, 303
- Abdomen, 613
 - acute, 1025
 - anatomy and physiology, 613–617
 - abdominal cavity, 614–616, 614f–616f
 - anatomic landmarks, 613f
 - location, 613
 - pelvic cavity, 616–617, 617f
 - auscultation, 635–636, 636f
 - examination techniques, 633–638
 - in adolescents, 1050
 - aorta, 645
 - in children, 1023–1025
 - in infants, 979–981
 - kidneys, 644
 - liver, 638–641
 - in older adult, 1149
 - in pregnancy, 1098–1099
 - spleen, 641–644
 - urinary bladder, 645

- health history, 617–618
 - bowel function, change in, 626
 - constipation, 627
 - diarrhea, 626–627
 - difficulty/painful swallowing, 625
 - flank pain and ureteral colic, 631, 632f
 - jaundice, 628–629, 628b
 - pain in abdomen, 618–625
 - urinary symptoms, 629–631
- health promotion and counseling, 649–653
- inspection, 634–635, 634f
- palpation, 637
 - deep, 637–638, 638f
 - light, 637, 637f
- percussion, 636–637
 - dullness, 636–637
 - tympany, 636
- physical examination, 128, 632
 - tips for, 632b–633b
- protuberant, 636, 646, 669t
- pulses in, 563–564, 563f
- quadrants of, 614, 614b, 614f
 - left lower quadrant, 614f, 615
 - left upper quadrant, 614f, 615
 - right lower quadrant, 614f, 615
 - right upper quadrant, 614f, 615
- recording findings, 649
- regions of, 614, 614f
- sounds in, 670t
- special assessment techniques, 646
 - abdominal wall mass, 649
 - appendicitis, 647–648
 - ascites, 646–647
 - cholecystitis, 648
 - ventral hernia, 648–649
- tender, 638, 671t–672t
- Abdominal aorta, 563, 563f, 614f, 615

- Abdominal aortic aneurysm (AAA), 569, 635
 - epidemiology of, 582
 - risk factors for, 582, 645
 - rupture, 645
 - screening for, 582
- Abdominal distention, 623
- Abdominal fullness, 625
- Abdominal masses, 637
 - in children, 1024
 - in infants, 981
- Abdominal pain, 618–625, 654t–657t
 - and associated symptoms, 624
 - anorexia, 625
 - early satiety, 625
 - hematemesis, 624
 - indigestion, 624
 - nausea and vomiting, 624
 - categories of, 618
 - referred pain, 620
 - somatic/parietal pain, 619
 - visceral pain, 619, 620f
 - in children, 1023
 - information in medical interview, 618b–619b
 - lower, 622
 - acute, 623
 - chronic, 623
 - upper, 620
 - acute, 620–621
 - chronic, 621
- Abdominal wall
 - localized bulges in, 668t
 - mass, 649
 - tenderness, 671t
- Abdominopelvic cavity, 613
- Abducens nerve (CN VI), 361, 845f, 846b, 863
- Abduction
 - finger, 780, 780f, 874, 874f

- hip, 797b, 798, 799f, 875
- shoulder, 766b, 872, 872f
- thumb, 781, 781f, 782, 874, 875f
- wrist, 779b, 779f
- Abduction stress test, 808b
- Abductor group, of hip muscles, 793, 793f
- ABI. *See* Ankle–brachial index (ABI)
- Abnormal uterine bleeding, 702b, 703
 - patterns of, 703b
- ABPM. *See* Ambulatory blood pressure monitoring (ABPM)
- Abrasion of teeth with notching, 437t
- Absolute risk difference, 207b
- Abstract thinking, in mental status examination, 261
- Abuse
 - clues to, in history taking, 93b
 - elder, 1162
 - substance, 1108–1109
- Acanthosis nigricans, 603
- Accessory muscles, in neck, 448, 449f, 455
- Accommodation, 357, 359
- Acetabulum, 792, 792f
- Acetylcholine (ACh), 242b, 243, 244f
- Achalasia, 625, 658t
- Achilles tendon, 811, 813
 - ruptured, 814
 - testing integrity of, 816
- Acholic stools, 629
- Acne, in adolescents, 343
- Acne vulgaris, 310t, 329t
 - primary lesions, 329t
 - secondary lesions, 329t
- Acoustic screening test, 1014, 1014b, 1014f
- Acquired immunodeficiency syndrome (AIDS), 180, 180b
- Acral melanoma, 318t
- Acral nevus, 318t
- Acrocyanosis, in newborns, 957, 959b, 973, 1072t
- Acromegaly, facies in, 352t

- Acromioclavicular joint, 760, 760f, 764, 764f, 768, 768b
- Actinic cheilitis, 430t
- Actinic keratoses, 313t, 314t, 1145, 1145f
- Actinic purpura, 330t
- Active listening, 44–45
- Active range of motion, 748, 756
- Activities of daily living (ADLs), 107, 1137
 - in history taking, 91, 91b
- Acute coronary syndrome, 502
- AD. *See* Alzheimer disease (AD)
- Adduction
 - finger, 780
 - hip, 797b, 799, 799f
 - shoulder, 766b
 - thumb, 781, 781f
 - wrist, 779b, 779f
- Adduction stress test, 808b
- Adductor group, of hip muscles, 793, 793f
- Adductor tubercle, 801, 801f, 805, 805f
- Adenomyosis, 703
- Adhesive capsulitis, 831t
- Adie pupil, 388t
- Adipose tissue, 283
- ADLs. *See* Activities of daily living (ADLs)
- Adnexa, 699–700, 700f
 - masses, 726t
 - during pregnancy, 1087
- Adolescents
 - acne in, 1064t
 - developmental tasks of, 1044b–1045b
 - development surveillance, 1043
 - cognitive development, 1044, 1044f
 - physical development, 1043
 - social and emotional development, 1044, 1044f
 - examination techniques for
 - abdomen, 1050
 - breasts, 1048–1049, 1048b

- ears, [1047](#)
- eyes, [1047](#)
- female genitalia, [1053–1054](#), [1054b](#), [1055f](#)
- head, [1047](#)
- heart, [1049](#), [1050b](#)
- lungs, [1048](#)
- male genitalia, [1050–1053](#), [1051f](#)
- mouth, [1047](#)
- musculoskeletal system, [1055–1056](#), [1057b–1059b](#)
- neck, [1047](#)
- nervous system, [1059](#)
- recording findings, [1060](#)
- rectum and anus, [1055](#)
- skin, [1047](#)
- somatic growth, [1047](#)
- vital signs, [1047](#)
- gender and sexual identity formation in, [1045–1046](#)
- health history in, [1041–1043](#)
 - building trust and rapport for, [8–9](#), [1041](#), [1041f](#)
 - confidentiality issue, [1041–1042](#)
 - HEEADSSS assessment, [1042](#), [1042b–1043b](#)
- health promotion and counseling, [1060–1061](#), [1061b](#)
- health supervision visits for, [1060](#), [1061b](#)
- physical examination of, [1046](#), [1046f](#)
- Advance directives, [56–57](#)
- Adventitia, artery, [561f](#), [562](#)
- Adventitious (added) lung sounds, [462–463](#), [462b](#), [466](#), [483t–484t](#)
- Adverse drug reaction, [90](#)
- Advisory Committee on Immunization Practices (ACIP), [184](#), [650](#)
- Adynamic ileus, [670t](#)
- Aerophagia, [626](#)
- Affect, in mental status examination, [253](#)
- Afferent pupillary defect, [379](#)
- Afterload, [498](#)
- Agency for Healthcare Research and Quality, [174b](#)
- Ages and Stages Questionnaire (ASQ), [938](#)
- AIDS. *See* Acquired immunodeficiency syndrome (AIDS)

- Aid to Capacity Evaluation (ACE), 26
- Airborne precautions, 123b
- Air conduction (AC), 398, 398f, 408, 408f
- Alcohol-based hand sanitizer, 122b
- Alcohol history, 94
- Alcohol use
 - screening for, 267
- Alcohol Use Disorders Identification Test-Consumption (AUDIT-C), 94, 177
- Alertness, 253b
- Allen cards, 365
- Allen test, 580–581, 580f
- Allergic rhinitis, 402, 410
- Allergy, 90
- Allis sign, 985
- Alopecia areata, 323t
- Alveolar mucosa, 419, 420f
- Alzheimer disease (AD), 264, 265b
- Ambiguous genitalia, 982
- Amblyopia, 1009
- Ambulatory blood pressure monitoring (ABPM), 227–228, 228b, 229b
- Ambulatory care clinic, health history taking in, 106
- Amenorrhea, 702b, 703, 1054
 - in adolescence, 1054
 - primary, 703
 - secondary, 703
- American Academy of Dermatology (AAD), 296
- American Academy of Neurology, 859, 860b
 - guidelines, 860b
- American Academy of Ophthalmology, 381
- American Academy of Pediatrics (AAP), 938, 940
- American Academy of Sleep Medicine, 470
- American College of Obstetricians and Gynecologists (ACOG), 718
- American Heart Association (AHA), 532
 - guidelines on high blood pressure, 237
 - Healthy Diet, 237
 - ideal cardiovascular health, concept of, 532

- American Urological Association, BPH symptom score, 740t
- Anabolic agents, for osteoporosis, 822
- Anagen effluvium, 322t
- Anal canal, 728, 728f
- Anal fissures, 731, 742t
 - in infant, 983
- Analgesic rebound, 914t–915t
- Anal margin, 729
- Anal reflex, 989
 - absent, 989
- Anal skin tags, 1029
- Anal sphincter
 - external, 729, 734
 - internal, 729
- Anal verge, 729
- Anasarca, 504
- Anatomic snuffbox, 777, 777f
- Aneroid sphygmomanometers, 221
- Aneurysm
 - abdominal aortic, 569, 635
 - epidemiology of, 582
 - risk factors for, 582, 645
 - rupture, 645
 - screening for, 582
 - femoral, 575
 - popliteal, 576
- Angel kisses, 958
- Angina pectoris, 478t–479t
- Angioedema, 430t
- Angle of Louis, 441, 508
- Angular cheilitis, 430t
- Anisocoria, 370, 388t, 863
- Anisometropia, 1009
- Ankle and foot joints, 811
 - anatomy of, 811–812
 - examination, 812
 - inspection, 812

- palpation, 813–814, 813f, 814f
- range of motion, 814, 814b
- special maneuvers, 815–816
- Ankle–brachial index (ABI), 578–580, 579f, 582
- Ankle reflex, in infant, 989–990, 989f
- Ankle sprains, 813
- Ankyloglossia, 968
- Ankylosing spondylitis, 789, 829t
- Ankylosis, 756
- Annulus fibrosis, 784
- Anorectal fistula, 742t
- Anorectal junction, 728, 728f, 729
- Anorectal ring, 729
- Anorexia nervosa, 625, 1053
- Anserine bursa, 803
- Anserine bursitis, 806
- Anterior axillary line, 444, 444f
- Anterior chamber, eye, 357, 357f
- Anterior cruciate ligament (ACL), 803, 808b–809b
 - injuries, 808, 809
- Anterior drawer sign, 808b
- Anterior naris, 399, 399f
- Anterior superior iliac spine, 613, 613f, 678, 679f, 792, 792f
- Anterior talofibular ligament, 811f, 812
- Anterior triangle, pelvis, 701
- Antidiuretic hormone (ADH), 630
- Antihelix, 396, 396f
- Antiresorptive agents, 822
- Anus, rectum, and prostate, 728
 - anatomy and physiology, 728–730, 728f, 729f
 - examination techniques, 732–733
 - patient without prostate, 736
 - patient with prostate, 733–736
 - health history, 730
 - anal warts and fissures, 731
 - bowel habits, change in, 731
 - pain on defecation, 731

- weak urinary stream, 731–732
- health promotion and counseling, 737–739
- physical examination, 732
- recording findings, 736
- Anxiety, 246–247, 246b, 263
 - chest pain in, 478t–479t
 - in health history, 246–247
 - with hyperventilation, 474t–475t
- Aorta, 489, 489f, 490
 - palpation of, 645
- Aortic dissection, chest pain in, 478t–479t, 502
- Aortic pulsations, identification of, 645, 645f
- Aortic regurgitation, 527
- Aortic valve, 491, 492f
 - stenosis, 542t–543t, 1073t
- Apex of the heart, 490
- Apgar scoring system, 948, 949b
- Aphasia, 254, 910t
 - Broca, 254, 910t
 - testing for, 254b
 - Wernicke, 254, 910t
- Aphonia, 910t
- Aphthous ulcers. *See* Ulcers, aphthous
- Apical impulse, 517–518, 517f, 518f
- Apley scratch test, 768b
- Apnea, 970
- Apocrine sweat glands. *See* Sweat glands, apocrine
- Appearance
 - in general survey, 215
 - in mental status examination, 252–253
- Appendicitis, 623, 647–648
 - acute, 654t–655t
 - McBurney point tenderness, 647, 647f
 - obturator sign, 648
 - psoas sign, 648
 - right-sided rectal tenderness, 648
 - Rovsing sign, 648

- Appendix, [615](#)
- Appropriate for gestational age (AGA), [951b](#), [952f](#)
- Aqueous humor, [357](#)
 - circulation of, [357](#), [357f](#)
- Areola, [593](#), [593f](#), [594](#)
- Argyll Robertson pupils, [388t](#)
- Arm
 - arteries of, [563](#), [563f](#)
 - lymph nodes of, [566](#), [566f](#)
 - physical examination, [571–573](#)
 - inspection, [571](#)
 - palpation, [571–573](#)
- Aromatase inhibitors, in breast cancer, [607](#)
- Arrhythmias, [542t–543t](#)
- Arterial arches, [563](#), [563f](#)
- Arterial bruits, [670t](#)
- Arterial insufficiency
 - chronic, [588t](#)
 - in feet, [589t](#)
- Arterial occlusion, acute, [577](#), [584t–585t](#)
- Arterial pulses, [498](#), [563](#)
 - in abdomen, [563](#), [563f](#)
 - abnormalities of, [546t](#)
 - in arms and hands, [563](#), [563f](#)
 - in legs, [564](#), [564f](#)
- Arteries, [561–564](#)
 - abdominal aorta, [563](#), [563f](#)
 - anatomy of, [561](#), [561f](#)
 - adventitia, [561f](#), [562](#)
 - intima, [561–562](#), [561f](#)
 - media, [561f](#), [562](#)
 - of arm, [563](#), [563f](#)
 - branching, [562](#)
 - of leg, [564](#), [564f](#)
- Arterioles, [562](#)
- Arteriovenous (AV) crossing, [392t](#)
- Arthralgia, [749](#)

- Arthritis
 - acromioclavicular, 831t
 - of elbow, 832t
 - gonococcal, 750
 - gouty, 824t–825t
 - of feet, 836t
 - in hands, 833t
 - monoarticular, 749
 - oligoarticular, 749
 - osteoarthritis, 824t–825t
 - hands, 833t
 - knee, 805, 807
 - rheumatoid, 824t–825t
- Articular capsule, 794
- Articular cartilage, 745
- Articular processes, vertebra, 783
- Articular structures, 748
- Ascites, 636
 - assessment for, 646–647
 - organ/mass with, 647, 647f
 - percussion for detection of, 646, 646f
 - test for shifting dullness, 646–647, 646f
- Ascitic fluid, 669t
- Ask Me Three approach, 50
- Aspirin, in colorectal cancer, 652
- Assessment, 5, 30, 146. *See also specific entries*
 - of adolescents, 1042–1043, 1042b–1043b
 - at birth, 947–948
 - comprehensive vs. focused, 78–79, 79b
 - documentation of, 148–149, 149b–152b
 - focused patient, 79, 79b
 - of newborn, 948, 949b
 - of pain, 234–235
- Assigned sex, 91b
- Asthma
 - in children, 1020
 - cough in, 476t

- dyspnea in, 472t–473t
- physical findings in, 486t
- Astigmatism, 365, 365f
- Ataxia, 848b, 855, 877
 - cerebellar, 880, 911t
 - sensory, 879, 880, 911t
- Ataxic breathing, 480t
- Atelectasis, 485t
- Atherosclerosis, 561
- Atherosclerotic plaque formation, 561–562, 562b
- Athetosis, 923t
- Atopic dermatitis, 308t
 - in infants, 1063t
- Atrial fibrillation, 503
- Atrial septal defect, 1049, 1075t
- Atrioventricular node, 497, 498f
- Atrioventricular (AV) valves, 491
- Atrophic glossitis, 438t
- Atrophy, 868
 - hypothenar, 869f
 - interosseous atrophy, 868, 868f
 - no hypothenar, 869f
 - no interosseous, 868, 868f
- Attention deficit disorder with hyperactivity (ADHD), 1033
- Attention, in mental status examination, 259
- Attentive listening, 44–45
- Attrition
 - bias, 206b
 - of teeth, 437t
- Auditory acuity, whispered voice test for, 406, 407b
- Auricle, 396, 397f
 - examination of, 404
- Auscultation, 122, 124b
 - abdomen, 635–636, 636f
 - chest, 460–463, 466
 - heart, 520–527
 - trachea, 345

- Auscultatory gap, 224
- Autism, 945, 1032
- Autonomic nervous system, 845
- Autonomic stimulation, 360, 360b
- Availability heuristic, 145b
- Axilla
 - anatomy, 594–595, 595f
 - inspection, 603
 - palpation
 - left axilla, 603–604, 603f
 - right axilla, 604
 - in physical examination, 127
- Axillary line
 - anterior, 444, 444f
 - midaxillary line, 444, 444f
 - posterior, 444, 444f
- Axillary lymph nodes, 566, 566f, 594–595, 595f, 604
 - anterior (pectoral) group, 594
 - apical (terminal) group, 595
 - central group, 595
 - infraclavicular (deltopectoral) group, 595
 - lateral (humeral or deep) group, 595
 - posterior (subscapular) group, 595
- Axillary temperature, 230
- Axiohumeral muscle group, 762, 762f
- Axioscapular muscle group, 761, 761f
- Axons, 841

B

- Babinski response, in newborns, 989
- Back, in physical examination, 127
- Back pain, low. *See* Low back pain
- Bacterial pneumonia, 476t
- Bacterial prostatitis, 743t
- Bacterial sinusitis, acute, 402, 410
- Bacterial tracheitis, 1018

- Bacterial vaginosis, [721t](#)
- Baker cyst, [806](#)
- Balanitis, [683](#)
- Balanoposthitis, [683](#)
- Ballard Scoring System, [948](#), [950f](#)
- Balloon sign, [810](#), [810f](#)
- Balloting of patella, [810](#), [810f](#)
- Barbeau test, [581f](#)
- Barlow test, [984](#), [985](#), [985f](#)
- Barrel chest, [455](#), [481t](#)
- Barrett esophagus, [622](#)
- Bartholin gland, [697f](#), [698](#), [698f](#), [709](#)
 - infection, [720t](#)
 - palpation of, [709](#)
- Basal cell carcinoma (BCC), [307t](#), [314t](#)
 - ear, [414t](#)
 - mimics, [314t](#)–[315t](#)
 - nodular, [314t](#)
 - superficial, [314t](#)
 - ulcerated, [315t](#)
- Basal ganglia, [843](#)
- Base of the heart, [490](#)
- BCC. *See* Basal cell carcinoma (BCC)
- Beau lines, [326t](#)
- Beckwith–Wiedemann syndrome, [968](#)
- Behavioral counseling, [161](#)
 - motivational interviewing, [168](#), [168b](#)
 - transtheoretical model for behavioral change, [166](#), [167b](#), [167f](#)
- Behavior, in mental status examination, [252–253](#)
- Bell palsy, [865](#)
- Benign melanocytic nevus, [306t](#), [312t](#)
- Benign prostatic hyperplasia (BPH), [731](#), [743t](#)
 - symptom score, [740t](#)
- Bias
 - in clinical research, [205](#)
 - attrition bias, [206b](#)
 - detection bias, [206b](#)

- performance bias, [206b](#)
- selection bias, [206b](#)
- explicit, [20](#)
- implicit, [19](#)
- skills to mitigate impact in clinical encounters, [20b–21b](#)
- Biceps, [762](#), [771](#)
- Bicipital tendinitis. *See* Tendinitis, bicipital
- Bigeminal pulse, [546t](#)
- Bile, [628](#)
- Biliary colic, [654t–655t](#)
- Bilirubin, [283](#), [628](#)
- Bimanual examination, [712–713](#), [713f](#)
- Biot breathing, [480t](#)
- Birthmarks, [960b](#)
- Bisferiens pulse, [546t](#)
- Bisphosphonates, for osteoporosis, [822](#)
- Black hairy tongue, [438t](#)
- Black stool, [663t](#)
- Bladder distention, [645](#)
- Blanchable lesions, [290](#)
- Bleeding, abnormal, [702b](#), [703](#), [703b](#)
- Bleeding gums, [422](#)
- Blepharitis, [386t](#)
- Blindness, legal, [366](#), [380](#)
- Blind spot, [358](#), [358f](#)
- Bloating, [621](#)
- Blood in urine, [731](#)
- Blood pressure (BP), [220–228](#), [499](#), [499f](#)
 - categories, [226–227](#), [226b](#)
 - factors affecting, [499b](#)
 - in infants, [954](#), [954f](#)
 - Korotkoff sounds, [225–226](#)
 - measurement of, [220](#), [506–507](#)
 - in-office methods for, [221b](#)
 - out-of-office methods for, [227–228](#), [228b](#), [229b](#)
 - potential sources of inaccuracy in, [223b](#)
 - sphygmomanometer for, [221–222](#)

- technique for, 222–226
- normal, 225
- Blount disease, 985, 1030
- Blue nevus. *See* Nevus, blue
- BMI. *See* Body mass index (BMI)
- Body fat, 218
- Body mass index (BMI), 169–170
 - calculation of, 218, 220, 220b
 - classification of weight by, 170b
 - and obesity, 213
 - online BMI Calculator, 220
- Body temperature, core, 230
- Bone conduction (BC), 398, 398f, 408, 408f
- Bone densitometry score, 820
- Bone mineral density (BMD), 819
- Bone spurs, 813
- Borborygmi, 635
- *Bordetella pertussis*, 187
- Bouchard nodes, 776, 778, 778f, 833t
- Boutonnière deformity, 833t
- Bowel habits, change in, 731
- Bowel obstruction, 623
 - acute, 656t–657t
- Bowel sounds, 635, 670t
 - changes in, 636
 - hyperactive, 635
 - hypoactive, 635
 - normoactive, 635
- BPH. *See* Benign prostatic hyperplasia (BPH)
- Brachial artery, 513, 563, 563f
 - stethoscope over, 224, 224f
- Brachial pulse palpation, 572, 572f
- Brachioradialis, 771, 771f
 - reflex, 888, 888f
- Bradykinesia, 848b
- Brain, 241, 841–843, 842f
 - brainstem, 842f, 843

- cerebellum, 842f, 843
- cerebral cortex, 842, 842f
- cerebral hemispheres, 841
- divisions of, 241
- gray matter, 842
- white matter, 842
- Branchial cleft cysts, 969
- Breast buds, 1048
- Breast cancer, 604, 610t
 - BRCA gene mutations in, 607
 - epidemiology, 605–606, 606b
 - peau d’orange appearance, 598
 - prevention, 606–607
 - risk assessment tools, 606, 606b
 - risk factors for, 606
 - screening, 607–609, 608b
 - visible signs of
 - abnormal contours, 611t
 - edema of skin, 611t
 - nipple retraction and deviation, 611t
 - Paget disease of nipple, 611t
 - retraction signs, 611t
 - skin dimpling, 611t
 - in women, 605–609
- Breast(s). *See also* Breast cancer
 - dimpling, 600
 - examination after mastectomy/breast reconstruction, 604–605
 - examination techniques, 597
 - inspection, 598–599, 598f–600f
 - palpation, 600–603, 600f–603f
 - female, 592, 592f
 - anatomy, 592–594, 592f, 593f, 594f
 - physiology, 594
 - health history, 596
 - breast discomfort/pain, 596
 - breast lump/mass, 596
 - nipple discharge, 596–597

- health promotion and counseling, 605–609
- male
 - anatomy, 595
 - cancer, 609
 - examination of, 604
- masses, 610t
- physical examination, 127, 597
- recording findings, 605
- ultrasound, 607
- Breast self-examination, 608b, 609
- Breath
 - malodor, 423
 - odors, 216
 - shortness of, 450
 - sounds, 447, 460–461, 466, 482t
 - bronchial, 461
 - bronchovesicular, 460
 - characteristics of, 461b
 - in infants, 972–973, 972b
 - tracheal, 461
 - vesicular, 460
- Breathing, 448
 - ataxic, 480t
 - audible sounds of, 454
 - Biot, 480t
 - Cheyne–Stokes, 480t
 - difficulty, 450, 464
 - expiration, 448
 - in infant, 970–971, 971b
 - inspiration, 448
 - normal, 448, 480t
 - obstructive, 480t
 - paradoxical, 971
 - periodic, 955, 970
 - rapid deep, 480t
 - rapid shallow, 450, 480t
 - rate and rhythm of, abnormalities in, 480t

- sighing respiration, 480t
- slow, 480t
- Breech babies, 952
- Bridging vein, 565, 565f
- Brief Pain Inventory, 235
- Bronchial breath sounds, 460, 482t
- Bronchiectasis, 476t
- Bronchitis
 - acute, 476t
 - chronic, 472t–473t, 476t, 485t
- Bronchophony, 463
- Bronchus, 447, 447f
- Brudzinski sign, 1019
- Bruits, 511
 - abdominal, 636, 636f, 670t
 - carotid, 127, 511, 1148
 - in older adults, 1127, 1149
- Brushfield spots, 1069t
- Buccal mucosa, 421, 421f
- Buerger disease, 580, 586t–587t
- Bulbar conjunctiva, 356, 357f
- Bulge sign, 809, 809f–610f
- Bulla, 289, 289f, 309t
- Bullous fixed drug eruption, 309t
- Bullous myringitis, 404, 416t
- Bundle of His, 498, 498f
- Bupropion SR, for tobacco cessation, 179
- Burrow, 311t
- Bursa, 748
 - elbow joint, 771
 - knee joint, 803
 - olecranon, 771, 771f
 - prepatellar, 803
 - psoas, 794, 797
 - semimembranosus, 803
 - subacromial subdeltoid, 762, 764
 - subscapular, 762

- suprapatellar, [803](#)
- trochanteric, [794](#), [797](#), [797f](#)
- Bursitis, [751](#)

C

- Café-au-lait spots, [787](#), [957](#), [960b](#)
- CAGE Questionnaire, [94](#), [177](#)
- Calcaneofibular ligament, [811f](#), [812](#)
- Calcaneus, [811](#), [811f](#)
- Calcific tendinitis. *See* Tendinitis, calcific
- Calcium supplementation
 - calcium carbonate, [822](#)
 - calcium citrate, [822](#)
 - for fractures prevention, [821](#)
- Callus, [837t](#)
- Canaliculitis, [378](#)
- Canal of Schlemm, [357](#), [357f](#)
- Cancer. *See also* Carcinoma
 - breast, [605–609](#)
 - cervical, [716–718](#)
 - colorectal, [652–653](#)
 - gastric, [654t–655t](#)
 - lung, [467–468](#)
 - oral and pharyngeal, [428–429](#)
 - ovarian, [718](#)
 - pancreatic, [656t–657t](#)
 - prostate, [737–739](#)
 - rectum, [742t](#)
 - sigmoid colon, [660t](#)
 - skin, [301–303](#)
 - testicular, [689–690](#)
 - thyroid, [349–350](#)
- Candidal diaper dermatitis, [1063t](#)
- Candidal vaginitis. *See* Vaginitis, candidal
- Candidiasis, [433t](#), [438t](#)
- Canker sore, [439t](#)

- Cannon a waves, 500
- Capacity, 26
- Capillaries, 562
- Capillary fluid exchange, 567, 567f
- Capillary leak syndrome, 583t
- Capillary osmotic pressure, 567
- Capillary refill time (CRT), in infant, 956
- Caput succedaneum, 962
- Carcinoma
 - of cervix, 723t
 - of floor of mouth, 439t
 - of lip, 431t
 - of penis, 692t
 - on tongue, 426, 426f
 - of vulva, 719t
- Cardiac apex, 490
- Cardiac conduction system, 497–498, 498f
- Cardiac cycle, events in, 492–495, 493f–495f
- Cardiac disease, in infants, 974, 974b
- Cardiac output, 498
- Cardiovascular disease (CVD), 530–531
 - global CVD risk calculators, 535–536, 535b
 - health disparities in, 533
 - racial and ethnic disparities, 533, 534b
 - sex and gender disparities, 533
 - lifestyle change and risk factor modification, 538–539
 - obesity and risk of, 172, 174
 - prevention, challenges of, 531–532
 - screening for risk factors, 534–538, 535b
 - diabetes, 536–537, 537f
 - dyslipidemias, 538
 - hypertension, 536
 - metabolic syndrome, 538
 - obesity, 538
 - smoking, 538
 - in U.S. women, 533b
- Cardiovascular sounds, with systolic and diastolic components, 556t

- Cardiovascular system, 489
 - anatomy and physiology, 489
 - arterial pulses and blood pressure, 498–499, 499f
 - cardiac chambers, valves, and circulation, 491, 492f
 - cardiac cycle, 492–495, 493f
 - changes over life span, 500–501
 - chest wall and auscultatory findings, 497, 497b, 497f
 - conduction system, 497–498, 498f
 - heart as pump, 498
 - heart murmurs, 496–497
 - heart sounds, splitting of, 495–496
 - jugular venous pressure and pulsations, 499–500, 500f
 - surface projections of heart and great vessels, 489–490, 489f, 491f, 492f
 - bedside maneuvers, 528, 528b
 - isometric handgrip, 529
 - standing and squatting, 528
 - transient arterial occlusion, 529
 - Valsalva maneuver, 528–529
 - examination techniques, 506
 - blood pressure and heart rate, 506–507
 - carotid arteries, 510–513
 - heart, 513–527
 - jugular venous pressure, 507–510
 - health history, 501–502
 - chest pain, 502–503
 - fainting, 505
 - palpitations, 503–504
 - shortness of breath, 504
 - swelling, 504–505
 - health promotion and counseling, 530–531
 - challenges of CVD prevention, 531, 531b–532b
 - health disparities in CVD, 533, 534b
 - lifestyle change and risk factor modification, 538–539
 - screening for risk factors, 534–538
 - physical examination, 127–128, 505–506
 - recording findings, 529, 530

- Carotene, 283, 628
- Carotenemia, 628
- Carotid artery, 338, 338f
 - auscultation, 510–511
 - examination of, 348
 - palpation, 511–512, 511f
 - paradoxical pulse, 513
 - stenosis, 511
 - thrills, 512
 - tortuous and kinked, 511
- Carotid bruit, 511, 1023
- Carotid pulse, 511
 - assessment characteristics of, 512b
- Carotid sinus, pressure on, 512
- Carpal bones, 773, 774, 774f
- Carpal tunnel, 775, 775f
 - syndrome, 782
- Cartilaginous joint, 745b, 747, 747f
- Castell sign, 642
- Cataracts, 363, 377, 381, 387t
 - nuclear, 387t
 - peripheral, 387t
- Cauda equina, 844
- Cauda equina syndrome, 753, 828t
- Cecum, 615, 615f
- Celiac artery, 563f, 564
- Cellulitis, 574, 586t–587t
- Centers for Disease Control and Prevention (CDC), 95, 121, 650, 940
 - hygiene recommendations, 122, 122b
 - standard and MRSA precautions, 121–122, 122f
 - transmission-based precautions
 - airborne precautions, 123b
 - contact precautions, 122b–123b
 - droplet precautions, 123b
 - reverse isolation, 123b
 - universal precautions, 122, 123b
- Central cyanosis, in infants, 957, 973, 973b

- Central nervous system (CNS), 241–244, 841
 - acetylcholine system, 243, 244f
 - brain, 241, 841–843, 842f
 - disorders of, 907t–908t
 - dopamine system, 243, 243f
 - networks in, 244
 - neurotransmitters from modulatory systems, 241, 242b
 - norepinephrine system, 242, 243f
 - serotonin system, 242, 242f
 - spinal cord, 241, 843–844, 843f–844f
 - structures and mental disorders, 268t–270t
- Cephalohematoma, 962, 1066t
- Cerebellar ataxia, 911t
- Cerebral hemispheres, 841
- Cerebral palsy, 945
- Cerebrum, 841
- Cerumen (wax), 396, 405
- Cervical broom, 711, 711b
- Cervical cancer, 716–718, 1079t
 - epidemiology, 716
 - prevention, 716–717
 - screening, 717–718, 717b
- Cervical lymph nodes, examination of, 343–345, 344f
- Cervical myelopathy, 827t
- Cervical os, shapes of, 723t
- Cervical radiculopathy, 827t
- Cervical scrape, 712b
- Cervical surface, variations in, 722t
- Cervical triangle
 - anterior, 337, 338f
 - posterior, 337, 338f
- Cervix, 698, 698f, 699, 700f
 - abnormalities of, 723t
 - inspection of, 710–711, 710f
- Chadwick sign, 1085
- Chalazion, 386t
- Chancre of primary syphilis, 431t

- Chancroid, [691t](#)
- Chemosis, [369](#)
- Cherry angiomas, [312t](#), [320t](#)
- Chest
 - anatomic descriptors of, [447b](#)
 - anterior, examination of, [464–466](#)
 - auscultation, [466](#)
 - inspection, [464](#)
 - palpation, [464–465](#), [464f](#), [465f](#)
 - percussion, [465](#), [465f](#)
 - circumference, [444](#), [444f](#)
 - disorders, physical findings in, [485t–486t](#)
 - expansion, assessment of, [456](#), [456f](#), [464](#), [464f](#)
 - findings along vertical axis, [441–443](#), [442f](#), [443f](#)
 - indrawing, [971](#)
 - locating findings on, [441–448](#)
 - posterior, examination of, [455–463](#)
 - auscultation, [460–463](#), [461b](#), [462b](#)
 - inspection, [455](#)
 - palpation, [455–457](#), [456f](#)
 - percussion, [457–460](#), [457f](#), [458b](#), [459f](#)
- Chest pain, [451](#), [478t–479t](#), [502](#)
 - in acute aortic dissection, [502](#)
 - causes of, [503](#)
 - extrapulmonary sources of, [452](#)
 - history of, [502–503](#)
 - sources of, [452b](#)
- Chest wall
 - abnormalities in childhood, [970](#)
 - anatomy, [441](#), [442f](#) (*See also* Thorax and lungs)
 - pain, [478t–479t](#)
- Cheyne–Stokes breathing, [480t](#)
- Chicken pox, [186](#)
- Chief complaint (CC), [12](#), [80](#), [80b](#), [81b](#), [81–82](#)
- Children
 - cognitive development, [938](#), [998](#), [1000–1001](#), [1001f](#)
 - cyanosis in, [1072t](#)

- developmental milestones
 - infants, 944b
 - 1 to 5 years, 998b–999b
- developmental quotient, 938–939, 939b
- development of, 936, 936f
 - early childhood, 997–999
 - middle childhood, 1000–1001, 1000b
 - principles of, 936b, 937, 937f
 - screening instruments for assessment of, 938
 - surveillance of, 937–939
- examination techniques, 1003–1004, 1003b–1004b
 - abdomen, 1023–1025
 - blood pressure, 1006–1007, 1006f, 1007b
 - body mass index, 1005, 1005b
 - ears, 1010–1014
 - eyes, 1008–1010
 - female genitalia, 1025–1029
 - head, 1008
 - head circumference, 1005
 - heart, 1020–1023
 - height, 1005
 - male genitalia, 1025
 - mouth and pharynx, 1015–1018
 - musculoskeletal system, 1030–1031
 - neck, 1018–1019
 - nervous system, 1031–1034
 - nose and sinuses, 1014–1015, 1015b
 - pulse rate, 1007, 1007b
 - rectum and anus, 1029
 - respiratory rate, 1008
 - skin, 1008
 - somatic growth, 1004–1005, 1004f
 - temperature, 1008
 - thorax and lungs, 1019–1020
 - vital signs, 1006–1008
 - weight, 1005
- growth charts for, 953

- health promotion in, 939–940, 939f, 1038–1040
 - anticipatory guidance, 941, 941b
 - health supervision visits, 940, 1038, 1039b
 - immunizations, 940
 - interaction with child and family, 940
 - key components of, 940–941, 941b
 - physical examination findings integration with, 940
 - screening procedures, age-specific, 940–941
- heart rhythm and blood pressure, abnormalities in, 1062t
- history taking in, 995, 995f
 - establishing rapport, 8, 995–996, 995f
 - family as resource, 997
 - hidden agendas, 997, 997f
 - multiple agendas, 996–997, 996f
 - working with families, 996
- language development, 938, 998
- musculoskeletal findings in, 1077t
- paradoxical breathing in, 971
- physical development, 937–938, 997–998, 1000
- physical examination, 1001–1003
 - parent–child interaction, 1001
 - younger children, 1001–1002, 1002f
- recording findings, 1034–1038
- sexual abuse, physical signs of, 1076t
- skin lesions in, 1065t
- social and emotional development, 938, 998, 1001
- teeth, pharynx, and neck, abnormalities of, 1071t
- vaccine-preventable diseases in, 1078t–1079t
- warts in, 1064t
- Chlamydia, screening for, 180–181
- *Chlamydia trachomatis*, 710, 711, 743t
- Cholecystitis, acute, 648, 654t–655t
- Chondrodermatitis helices, 414t
- Chorea, 923t
- Chorioretinitis, healed, 394t
- Chronic obstructive pulmonary disease (COPD), 472t–473t, 486t, 490
- Chronic pain, 233. *See also* Pain

- Chvostek sign, 964
- Circumlocutions, 254
- Cisgender, 92b
- Clavicle, 760, 760f
- Cleft palate, 968
- Clinical breast examination, 607, 608b
- Clinical encounter. *See also* Patient-clinician relationship, building of
 - approach to, 2–3, 3f, 77–78
 - clinician-centered approach, 2
 - enhanced Calgary–Cambridge Guides, 3, 3f
 - patient-centered approach, 2
 - clinical skills for, 1–2
 - documentation of, 32–33, 33f, 33b
 - structure and sequence of, 4, 4b
 - closing encounter, 17
 - explaining and planning, 15
 - gathering information, 12–15
 - initiating encounter, 5–11, 5f, 6b, 6f, 6b
 - physical examination, 15, 15f
 - therapeutic alliance with patients, 2, 2f, 5
- Clinical ethical dilemma, 26
 - approach to, 26–29
 - example of, 27b
- Clinical evidence, evaluation of, 193–194
 - communication to patients, 208–209
 - critically appraising clinical evidence, 205–208
 - evaluating diagnostic tests, 195–201
 - history/physical examination findings to support diagnostic reasoning, 194, 195b
 - screening tests and, 201–205
- Clinical interview, 77, 77f. *See also* Clinical encounter
- Clinical reasoning, process of, 135
 - basic structure of, 137, 137b
 - clinical hypothesis, 140–144, 140b, 141b
 - diagnostic and treatment strategy, 144–145
 - gathering initial patient information, 137
 - organizing and interpreting clinical information, 137–139

- problem representation, 139–140, 139b–140b
- testing hypotheses and working diagnosis, 144
- worst-case scenario, 144
- cognitive error in, 145–146
 - anchoring bias, 145b
 - availability heuristic, 145b
 - confirmation bias, 145b
 - diagnostic momentum, 145b
 - framing effect, 145b
 - representation error, 145b
 - rules for good decision making, 146b
 - visceral bias, 145b
- documentation of, 146
 - assessment and plan, 148–152, 148b–152b
 - semantic qualifiers, use of, 147, 147b
 - summary statement (problem representation), 146–147
- dual processing theory, 136
 - hypothetico-deductive system, 136
 - intuitive system, 136
- key elements of, 136f
- oral presentation and, 154–156
- Clinical record, 32. *See also* Electronic health record (EHR)
 - documentation of, 33, 33f
 - example of, 34t–39t
 - quality, checklist for, 31b–32b
 - review of, 5–6, 5f
- Clinical skills, 1. *See also* Clinical encounter
- Clitoris, 697, 697f
- Clonus, 891
- Clostridia tetani, 186
- *Clostridium difficile* infection, 626, 627
- Clubbing
 - of fingers, 325t
 - of nails, 454
- Clubfoot, 986
- Coarctation of aorta, 1006, 1023
- Cochlea, 397f, 398

- Cochlear nerve (CN VIII), 397f, 398
- Coefficient of variation, 205
- Cognition, defined, 259
- Cognitive decline, age-related, 265b
- Cognitive disability, 998, 1032
- Cognitive functions, 259
 - attention, 259
 - higher, 260–262
 - abstract thinking, 261
 - calculations, 261
 - constructional ability, 261–262, 262f
 - information and vocabulary, 260
 - memory, 260
 - in mental status examination, 259–262
 - new learning ability, 260
 - orientation, 259
- Cold sore, 430t
- Colles fracture, 777
- Colonoscopy, in colorectal cancer, 653
- Colorectal cancer, 652–653
 - epidemiology, 652
 - prevention, 652
 - risk factors, 652
 - screening for, 652–653, 653b
 - guidelines on, 653
- Color vision, testing for, 367, 367f
- Coma, 253b
 - metabolic, 930t
 - structural, 930t
- Communication. *See also* Interviewing, skilled
 - broaching sensitive topics, 53, 53b
 - challenging patient situations, 60
 - altered state or cognition, 62
 - angry/aggressive patient, 63, 63f
 - confusing narrative, 62
 - discriminatory patient behavior, 64–65
 - dying patients, 68, 68f

- emotional lability, 63
- flirtatious patient, 64
- hearing loss, 65–66
- limited intelligence, 66
- limited language proficiency, 67–68
- low health literacy, 67
- low literacy, 67
- low or impaired vision, 66
- nonadherent patient, 67
- personal problems, 66
- silent patient, 61
- talkative patient, 61–62
- disclosing serious news, 57–58, 57b
- informed consent, 53–54
- interpreter, working with, 54–56, 55b
- interprofessional, 59–60, 59f, 60b
- nonverbal, 52, 52f
- verbal, 50–51
- Compartment syndrome, 586t–587t
- Composite test, shoulder joint, 767, 770b
- Comprehensive assessment, 78, 79b
- Compulsions, 257b
- Conductive hearing loss, 398, 401, 408, 417t
- Condylar joints, 747, 747f, 757
- Condyloma acuminatum, 691t, 719t
- Condyloma latum, 719t
- Cone of light, 397, 397f
- Confidentiality, adolescents and, 1041–1042
- Confirmation bias, 145b
- Confusion Assessment Method (CAM), 266, 266b–267b, 1160
- Congenital adrenal hyperplasia, 982
- Congenital dermal melanocytosis, 957, 960b
- Conjunctiva, 356, 357
 - bloodshot, 356
 - bulbar, 356
 - inspection of, 369, 369f
 - palpebral, 356

- Conjunctivitis, 382t
- Consolidation, 482t, 485t
- Constipation, 627, 662t
 - medication-induced, 627
 - primary/functional, 627
 - secondary/organic, 627
- Constitutional delay, 1051
- Constitutional symptoms, 211. *See also* Health history
- Constructional ability, in mental status examination, 261–262, 262f
- Contact dermatitis, allergic, 309t
- Contact diaper dermatitis, 1063t
- Contact precautions, 122b–123b
- Continuous murmurs, 526b. *See also* Murmur(s)
- Contraception methods
 - barrier, 1116t
 - implantable, 1116t
 - natural, 1116t
 - pharmacologic/hormonal, 1116t
 - surgery, 1116t
- Contrast sensitivity, testing of, 368
- Control event rate (CER), 207b
- Convergence, testing for, 373, 373f
- Cooper ligaments, 593
- COPD. *See* Chronic obstructive pulmonary disease (COPD)
- Coracoid process, 764, 764f
- Core body temperature, 230
- Cornea
 - inspection of, 369, 369f
 - opacities of, 387t
- Corneal arcus, 387t
- Corneal light reflex test, 1009, 1009f
- Corneal scar, 387t
- Corneal ulcers, 363
- Corona, 677, 677f
- Coronary artery disease (CAD), 569
- Coronary heart disease (CHD), chest pain in, 502
- Corpus, uterus, 699

- Corpus cavernosum, 677, 677f
- Corpus spongiosum, 677, 677f
- Corticospinal tract, 843
- Corynebacterium diphtheriae, 187
- Costovertebral angle (CVA), 616, 616f
 - tenderness, 616, 644, 644f
- Cotton-wool spots, 394t
- Cough, 450–451
 - acute, 450
 - chronic, 450
 - and hemoptysis, 476t–477t
 - subacute, 450
 - syncope, 542t–543t
- Cover–uncover test, 371, 389t, 1009, 1009f
- Cozen test, 773, 773f
- Crackles, 462, 462b, 483t
 - coarse, 483t
 - fine, 483t
 - of heart failure, 462
 - in infants, 973
- Cranial nerves, 844, 845, 845f, 846b–847b, 862b
 - of children, 1033, 1033b–1034b
 - I (olfactory), 846b, 862b
 - examination of, 862–863, 862b
 - II (optic), 846b, 862b
 - examination of, 863
 - III (oculomotor), 846b, 862b
 - examination of, 863–864
 - IV (trochlear), 846b, 862b
 - examination of, 863–864
 - IX (glossopharyngeal), 846b, 862b
 - examination of, 866
 - of newborn/infant, 987, 988b
 - V (trigeminal), 846b, 862b
 - examination of, 864–865, 864f
 - VI (abducens), 846b, 862b
 - examination of, 863–864

- VII (facial), [846b](#), [862b](#)
 - examination of, [865–866](#), [865f](#)
- VIII (vestibulocochlear), [846b](#), [862b](#)
 - examination of, [866](#)
- X (vagus), [847b](#), [862b](#)
 - examination of, [866](#)
- XI (spinal accessory), [847b](#), [862b](#)
 - examination of, [867](#), [867f](#)
- XII (hypoglossal), [847b](#), [862b](#)
 - examination of, [867](#)
- Cranial vault, asymmetry of, [962](#)
- Craniosynostosis, [1066t](#)
- Craniotabes, [963](#)
- Cremasteric reflex, [1025](#)
- Crepitus, [456](#), [755](#)
- Crescendo–decrescendo murmur, [526b](#)
- Crescendo murmur, [526b](#)
- Cricoid cartilage, [339](#), [339f](#)
- Crohn disease, [660t](#)
- Crossed body adduction test, [768b](#)
- Crossed straight-leg test, [197](#)
- CrossFit, [24](#)
- Cryptorchidism, [684](#), [688](#), [693t](#), [1025](#)
- Cultural humility, [21–23](#), [21b](#), [23b](#)
 - defined, [21](#)
 - dimensions of, [21b](#)
 - collaborative partnerships, [22](#)
 - respectful communication, [22](#)
 - self-awareness, [28](#)
 - 5Rs of, [23](#), [23b](#)
- Cushing syndrome
 - facies in, [352t](#)
 - pink–purple striae in, [635](#)
- Cutaneous cyst, [414t](#)
- Cutaneous horn, [313t](#)
- Cuticle, [283–284](#), [283f](#)
- Cutis marmorata, [957](#)

- Cutis rhomboidalis nuchae, [302](#), [330t](#)
- CVA. *See* Costovertebral angle (CVA)
- CVD. *See* Cardiovascular disease (CVD)
- Cyanosis, [283](#), [454](#)
 - in children, [1072t](#)
- Cystitis, [630](#)
- Cystocele, [700](#), [711](#), [720t](#)
- Cystourethrocele, [720t](#)
- Cysts
 - branchial cleft, [969](#)
 - breast, [610t](#)
 - cutaneous, [414t](#)
 - epidermal inclusion, [311t](#), [312t](#)
 - epidermoid, [684](#), [684f](#)
 - nabothian, [722t](#)
 - ovarian, [726t](#)
 - pilar, [311t](#), [312t](#)
 - subcutaneous, [311t](#)
 - thyroglossal duct, [968](#), [969](#), [969f](#)

D

- Daytime sleepiness, [453](#)
- DBP. *See* Diastolic blood pressure (DBP)
- Decisional capacity, [26](#)
 - elements of, [26b](#)
- Decrescendo murmur, [526b](#). *See also* Murmur(s)
- Deep fascia, breast, [593](#)
- Deep tendon reflexes, [850](#)
 - in children, [1033](#)
 - in newborns, [988–989](#), [989f](#)
- Deep venous thrombosis (DVT), [570](#), [578](#), [584t–585t](#)
- Defecation, pain on, [731](#)
- Defining features, [141](#), [142f](#)
- Delayed puberty, [708](#)
 - in females, [1053](#), [1054](#)
 - in males, [1050](#), [1051](#)

- Delirium, [266](#), [1160](#)
 - clinical features, [271t](#)
 - Confusion Assessment Method (CAM) for screening of, [266b–267b](#)
 - in hospitalized patients, [266](#)
 - in older adults, [1131](#), [1160](#)
- Deltoid ligament, [811f](#), [812](#)
- Delusions, [257b](#)
- Dementia, [242](#), [249–250](#), [258](#), [264–265](#), [265b–266b](#), [1160](#)
 - clinical features, [271t](#)
 - and delirium, [271t](#)
 - frontotemporal, [264](#), [266b](#)
 - major syndromes, [264](#)
 - in older adults, [1131](#), [1160](#), [1161b](#)
 - screening for, [276t](#), [264–265](#)
 - Mini-Cog, [276t](#)
 - Montreal Cognitive Assessment (MoCA), [277t](#)
 - vascular, [264](#), [266b](#)
- Denosumab, for osteoporosis, [823](#)
- Dental caries, [428](#)
 - in childhood, [1016](#), [1071t](#)
- Dentate line, [729](#)
- Denture stomatitis, [424](#)
- Deoxyhemoglobin, [283](#)
- Dependent edema. *See* Edema, dependent
- Depersonalization, [257b](#)
- Depression, [247](#), [263](#)
 - in health history, [247–249](#)
 - high-yield screening questions for, [248b](#)
 - risk factors for, [247](#)
 - screening for, [263](#)
 - Geriatric Depression Scale (Short Form), [273t](#)
 - Patient Health Questionnaire (PHQ-9), [274t–275t](#)
- De Quervain tenosynovitis, [777](#), [778](#), [781](#)
- Derealization, [257b](#)
- Dermatitis
 - atopic, [308t](#), [1063t](#)
 - herpetiformis, [289](#)

- nummular, 308t
- rhus, 309t
- seborrheic, 307t, 313t, 343, 368
- Dermatofibroma, 310t, 312t
- Dermatomes, 850, 884, 884f
- Dermis, 282, 282f, 283
- Dermoscope, use of, 291, 291f
- Detection bias, 206b
- Detrusor muscle, 616
- Developmental dysplasia of the hip, 984
- Dextrocardia, 490
 - with situs inversus, 517
- Diabetes mellitus, screening for, 169–170, 169b
- Diabetic retinopathy, 381
- Diagnostic and Statistical Manual of Mental Disorders (DSM-5), 171, 244
- Diagnostic momentum, 141b
- Diaper dermatitis
 - candidal, 1063t
 - contact, 1063t
- Diaphoresis, 454
- Diaphragm, 448
- Diaphragmatic excursion, 459, 459f
- Diarrhea, 626–627, 659t–661t
 - acute, 626, 659t
 - chronic, 626, 659t
 - defined, 626
 - drug-induced, 659t
 - medications and, 626
 - nosocomial, 626
 - osmotic, 661t
 - persistent, 626
 - secretory, 661t
 - voluminous, 661t
- Diastasis recti, 648, 668t, 980, 1084
- Diastole, 493, 494, 494f, 495, 495f
- Diastolic blood pressure (DBP), 224, 225, 226b, 1184
- Diastolic murmurs, 523, 525, 525b, 555t. *See also* Murmur(s)

- early, [525](#), [525b](#)
- gradations of, [527b](#)
- late diastolic, [525](#), [525b](#)
- middiastolic, [525](#), [525b](#)
- Diastolic pressure, [507](#)
- Diet and nutrition, counseling guidelines for, [174–176](#), [175b](#), [175f](#)
- Dietary Approaches to Stop Hypertension (DASH) diet, [237](#)
- Differential diagnosis, [194](#)
 - memory aids for, [141b](#)
- Diffuse idiopathic hyperostosis (DISH), [829t](#)
- Digital breast tomosynthesis (DBT), [607](#), [609](#)
- Digital rectal exam (DRE), [734](#), [734f](#)
- Digital sphygmomanometers, [222](#)
- 5 α dihydrotestosterone, [679](#)
- DIP. *See* Distal interphalangeal joint (DIP)
- Diphtheria, [186](#), [433t](#)
- Diplopia, [361](#), [364](#), [863](#)
 - binocular, [863–864](#)
 - horizontal, [364](#)
 - monocular, [863](#)
 - vertical, [364](#)
- Disc herniation, [784](#)
- Discoid lupus erythematosus, [290](#)
- Discriminating features, [141](#), [142f](#)
- Disease/illness distinction model, [2](#)
- Disequilibrium, [413t](#)
- Distal interphalangeal joint (DIP), [774](#), [774f](#), [778](#), [778f](#)
- Distal radioulnar joint, [773](#), [774f](#)
- Distal symmetric polyneuropathy (DSPN), [906](#)
- Diverticulitis, [623](#)
 - acute, [656t–657t](#)
- Dizziness, [401–402](#), [413t](#), [855–856](#)
- Dolichocephaly, [962](#)
- Dopamine, [242b](#), [243](#), [243f](#)
- Dorsalis pedis (DP) artery, [564](#), [564f](#)
 - pulse, [577](#), [577f](#)
- Dorsiflexors, [811](#)

- Double vision. *See* Diplopia
- Down syndrome, 1068t
- Dress
 - in general survey, 216
 - in mental status examination, 253
- Drop-arm test, 770b
- Droplet precautions, 123b
- Drug-induced rhinitis, 402
- Drusen, 377, 394t, 1147, 1147f
 - hard, 377, 377f
- Dual-energy x-ray absorptiometry (DEXA), 820
- Dual processing theory, 136
- Duloxetine, for low back pain, 818
- Duodenum, 614f, 615
- Dupuytren contractures, 777, 834t
- Dutasteride, 737
- DVT. *See* Deep venous thrombosis (DVT)
- Dysarthria, 254, 910t
- Dysconjugate gaze, 371, 389t
 - cranial nerve abnormalities and, 389t
 - developmental disorders and, 389t
- Dysdiadochokinesis, 878
- Dysequilibrium, 402
- Dysmenorrhea, 702b, 703
 - primary, 703
 - secondary, 703
- Dysmetria, 879
- Dyspepsia, 621, 654t–655t
- Dysphagia, 625, 658t
- Dysphonia, 254, 910t
- Dysplastic nevus, 317t
- Dyspnea, 450, 472t–475t, 504
- Dystonia, 923t
- Dysuria, 630

E

- Ear. *See also* Hearing loss
 - anatomy and physiology, 396–399, 397f
 - equilibrium, 398–399
 - external ear, 396–397, 396f
 - hearing pathways, 398, 398f
 - inner ear, 398–399, 398f
 - middle ear, 397–398, 397f
 - examination techniques
 - auditory acuity or gross hearing, 406, 407b
 - auricle, 404
 - conductive vs. sensorineural hearing loss, 407–408
 - ear canal and tympanic membrane, 404–406, 404b–405b
 - health history, 400
 - dizziness and vertigo, 401–402
 - earache and ear discharge, 401
 - hearing loss, 400–401
 - tinnitus, 401
 - health promotion and counseling, 411–412
 - hearing loss
 - patterns of, 417t
 - screening for, 412
 - lumps on or near, 414t
 - physical examination, 126, 403
 - recording findings, 411
 - tympanic membrane
 - abnormalities of, 415t–416t
- Earache, 401
- Ear canal, 396, 397f
 - examination of, 404, 404b–405b, 405
- Ear discharge, 401
- Eardrum. *See* Tympanic membrane
- Early Language Milestone Scale (ELM Scale-2), 938
- Ecchymosis, 321t
 - of abdominal wall, 635
- Eccrine sweat glands. *See* Sweat glands, eccrine
- E-cigarettes, 178b
- Ectopic pregnancy, 704, 726t

- Ectropion, 369, 385t
- Edema, 213, 504–505
 - dependent, 504
 - mechanisms for development of, 567
 - peripheral, 501, 583t
 - pitting, 567, 578, 578f, 583t
 - pretibial, 574, 574f
 - pulmonary, 501
 - scrotal, 692t
- Effusion
 - of knee joint, 806, 806f, 809–810
 - otitis media with, 416t
 - pericardial, 975
 - pleural, 448, 459, 459f, 486t
 - serous, 406, 416t
- Egophony, 463
- Ejaculatory duct, 678
- Ejection fraction (EF), 498
- Elbow joint, 771
 - anatomy of, 771, 771f
 - bones, 771
 - bursa, 771
 - muscles, 771
 - examination, 771
 - inspection, 772
 - palpation, 772, 772f
 - range of motion, 772, 773b
 - special maneuvers, 773f, 774
 - swollen/tender, 832t
- Elder abuse
 - definition of, 172
 - screening for, 172
 - statistics about, 178b
- Electrocardiogram (ECG), 498
- Electronic health record (EHR), 6, 32–33, 68, 152
 - patient-centeredness in use of, 33, 33f
 - Patient Problem List in, 153–154, 153b

- skills for use of, 33b
- Electronic nicotine delivery systems (ENDS), 178b
- Electronic thermometer, 230, 230f
- Emergency care, health history taking in, 106–107, 107f
- Empathy, 47–48
- Empty can test, 770b
- Endocervical brush, 712b
- Endolymph, 398
- Endometrial polyps, 703
- Endometriosis, 705
- Enterocoele, 700, 701
- Entropion, 385t
- Environment
 - for clinical encounter, 5–6
 - for physical examination, 115
- Epicondylitis, 832t
- Epidermal inclusion cyst, 311t, 312t
- Epidermis, 282, 282f, 283
- Epidermoid cyst
 - scrotal, 684, 684f
 - vulva, 719t
- Epididymal cyst, 694t
- Epididymis, 677f, 678
 - abnormalities of, 694t
 - palpation of, 685
- Epididymitis, 684, 1025
 - acute, 694t
 - tuberculous, 694t
- Epigastric hernia. *See* Hernia, epigastric
- Epigastric pain, 621
- Epiglottitis, acute, 1018
- Epilepsy, 858
- Episcleritis, 363, 386t
- Epispadias, 683
- Epistaxis, 403, 410
- Epitrochlear nodes, palpation of, 573, 573f
- Epstein pearls, 968

- Equipment, for physical examination, [116](#), [116b–118b](#)
 - dermoscope, [116b](#)
 - ophthalmoscope, [116b](#)
 - otoscope, [116b](#)
 - reflex hammer, [116b](#)
 - sphygmomanometer, [116b](#)
 - stethoscope, [116b](#)
 - thermometer, [116b](#)
 - tuning forks, [116b](#)
 - vaginal speculum, [116b](#)
 - visual acuity card/chart, [116b](#)
- Erosions (primary lesions), [290](#)
- Erythema nodosum, [586t–587t](#)
- Erythema toxicum, [959b](#), [1063t](#)
- Erythroplakia, [425](#), [439t](#)
- Esophageal cancer, [658t](#)
- Esophageal dysphagia, [625](#), [658t](#)
- Esophageal spasm, diffuse, [478t–479t](#), [658t](#)
- Esophageal stricture, [658t](#)
- Esotropia, [368](#)
- European Randomized Study of Screening for Prostate Cancer (ERSPC), [737](#)
- Eustachian tube, [397–398](#), [397f](#)
- Evidence-based clinical practice, [193](#), [193f](#)
- Exophthalmos, [377](#), [385t](#)
- Exostosis, [398](#), [405](#), [405f](#)
- Exotropia, [368](#)
- Experimental event rate (EER), [207b](#)
- Explicit bias, [20](#)
- Extension
 - elbow, [872](#), [873f](#)
 - finger, [780](#), [873](#), [874f](#)
 - hip, [797b](#), [798](#), [875](#)
 - knee, [807b](#), [876](#), [876f](#)
 - shoulder, [766b](#)
 - thumb, [780](#), [780f](#)
 - wrist, [779b](#), [779f](#), [873](#), [873f](#)

- Extensor group, of hip muscles, 793, 793f
- External elastic laminae, 562
- External hemorrhoids, 741t
- External inguinal ring, 678, 679f
- External jugular vein, 338, 338f, 507–508, 507f
- External os of cervix, 699, 699f
- External pterygoid, 757, 757f
- External rotation lag test, 769b
- External rotation resistance test, 770b
- External urethral sphincter, 616
- Extraarticular structures, 748
- Extrahepatic jaundice, 628
- Extraocular muscles, 360–361
 - and actions, 360b
 - cardinal directions of gaze and CN innervation, 361, 361f
 - examination of, 371–373, 372f
- Exudates
 - hard, 394t
 - soft, 394t
- Exudative tonsillitis, 432t
- Eye
 - anatomy and physiology, 355–358, 355f–357f
 - autonomic nerve supply, 360, 360b
 - extraocular movements, 360–361, 360b, 361f
 - visual fields, 358, 358f
 - visual pathways, 358–359, 359f
 - cup-to-disc ratio, 1146, 1146f
 - dysconjugate gaze, 389t
 - ectropion, 1146
 - examination techniques
 - color vision, 367, 367f
 - conjunctiva and sclera, 369, 369f
 - contrast sensitivity, 368
 - cornea and lens, 369
 - extraocular muscles, 371–373, 372f
 - eyebrows, 368
 - eyelids, 368–369

- eye position and alignment, 368
- iris, 370, 370f
- lacrimal apparatus, 369
- pupils, 370–371
- visual acuity, 365–366
- visual fields, 366–367, 366f, 367f
- fundi
 - light-colored spots in, 394t
 - red spots and streaks in, 393t
- health history, 361
 - double vision, 364
 - pain, redness, or tearing, 363
 - vision changes, 362–363
- health promotion and counseling, 380
 - glaucoma, screening for, 381
 - UV-related eye injuries, 381
 - visual impairment, 380–381
- lumps and swellings in and around, 386t
- opacities of cornea and lens, 387t
- ophthalmoscopic examination, 373
 - optic disc and retina inspection, 375, 375b–377b
 - steps for using ophthalmoscope, 374b
- optic disc
 - abnormalities of, 391t
 - variations of, 390t
- physical examination, 126, 364–365
- presbyopia, 1146
- pupillary abnormalities, 388t
- recording findings, 379–380
- red eyes, 382t–383t
- retinal arteries and arteriovenous crossings
 - hypertensive, 392t
 - normal, 392t
- special techniques
 - evertng upper eyelid for foreign body, 378–379, 378f, 379f
 - eye protrusion, 377
 - nasolacrimal duct obstruction, 378

- swinging flashlight test, [379](#), [379f](#)
- variations and abnormalities of eyelids, [385t](#)
- visual field defects, [384t](#)
- Eyelid patch, [960b](#)
- Eyelids, [355f](#)
 - inspection of, [368–369](#)
 - variations and abnormalities of, [385t](#)
- Eye movements, abnormalities in, [368](#)

F

- FABER (Flexion, ABduction, External Rotation) test, [800](#), [800f](#)
- Faces Pain Scale–Revised (FPS-R), [235](#)
- Facial asymmetry, in TMJ disorders, [758](#)
- Facial expression
 - in general survey, [216](#)
 - in mental status examination, [253](#)
 - observation of, [216](#), [343](#)
- Facial nerve palsy, [963](#), [1067t](#)
 - congenital, [988](#)
- Facial paralysis, types of, [926t](#)
- Facial swelling, [352t](#)
- Facies, abnormal, [352t](#)
- Fagan nomogram, [201](#), [202b](#), [202f](#)
- Failure to thrive, [953](#)
- Fainting, [505](#). *See also* Syncope
 - from conversion disorder, [544t–545t](#)
- Fallopian tube, [699](#), [700f](#)
- Falls prevention, in older adults, [823](#), [823b](#)
- Family history, [90](#)
- Fasciculations, [763](#), [867](#)
- Fat feet, [836t](#)
- Fatigue, [212](#)
 - in health history, [212](#)
- Fecal blood testing, [651](#), [652](#)
- Fecal impaction, [660t](#)
- Feet

- abnormalities of
 - acute gouty arthritis, 836t
 - flat feet, 836t
 - hallux valgus, 836t
- of newborns and infants, 986, 986f
- Felon, 835t
- Female breast. *See* Breast(s)
- Female genitalia, 697
 - anatomy and physiology, 697
 - adnexa, 699–700, 700f
 - lymphatics, 701
 - pelvic floor, 700–701, 700f
 - uterus, 699, 699f
 - vagina, 698, 698f
 - vulva, 697–698, 697f, 698f
 - examination technique
 - bimanual examination, 712–714, 713f
 - cervical cytology, obtaining specimens for, 711, 711b–712b
 - external, 708–709, 709f
 - hernias, 715
 - internal, 709–711, 710f
 - pelvic floor muscles, 714
 - rectovaginal examination, 714–715, 714f
- health history, 701–702
 - abnormal bleeding, 703, 703b
 - amenorrhea, 703
 - dysmenorrhea, 703
 - menarche and menses, 702–703
 - menopause, 704
 - menstrual patterns, 702
 - pelvic pain, 704–705
 - premenstrual syndrome, 703
 - vulvovaginal symptoms, 705
- health promotion and counseling, 716
 - cervical cancer, 716–718
 - menopause and hormone replacement therapy, 718
 - ovarian cancer, 718

- physical examination, 705–706
 - examining equipment, 707–708, 707f
 - positioning, 706
 - tips for patients and clinicians, 706b
- recording findings, 715–716
- special techniques
 - urethritis, assessment of, 715, 715f
- Femoral aneurysm, 575
- Femoral artery, 564, 564f, 678, 679f
- Femoral canal, 678, 679f
- Femoral hernias, 678, 686, 695t
- Femoral pulse, 575, 575f
- Femoral sheath, 679
- Femoral vein, 678–679, 679f
- Femur, 792, 800, 801, 801f
- Fetal alcohol syndrome, 1008, 1067t
- Fetal exposure to diethylstilbestrol (DES), 723t
- Fever, 230
 - causes of, 230
 - in health history, 212
 - in infants, 956
 - shaking chills and, 212
- Fever blister, 430t
- Fibroadenoma, 610t
- Fibroids, 705, 725t
- Fibromyalgia syndrome, 824t–825t
- Fibrous joints, 745b, 748, 748f
- Fibrous papule, 315t
- Fibula, 811
- Fimbriae, 699, 700f
- Finasteride, 737
- Finger-to-nose test, 879
- Finkelstein test, 781, 781f
- Fissured tongue, 438t
- Flank pain, 631
- Flatus, 626
- Flexion

- elbow, [872](#), [872f](#)
- finger, [780](#), [780f](#)
- hip, [797b](#), [798](#), [798f](#), [875](#), [875f](#)
- knee, [807b](#), [876](#), [876f](#)
- shoulder, [766b](#)
- thumb, [780](#), [780f](#)
- wrist, [779b](#), [779f](#)
- Flexion deformity of hip, [800](#)
- Flexor group, of hip muscles, [792](#), [793f](#)
- Flexor retinaculum, [775](#), [775f](#)
- Flexor tenosynovitis (trigger finger), [776](#)
- Floating ribs, [443](#)
- Foam cells, [562](#)
- Focal heel tenderness, [813](#)
- Focused patient assessment, [79](#), [79b](#)
- Follicle-stimulating hormone (FSH), [679](#)
- Folliculitis, bacterial, [310t](#)
- Fontanelles, [961–962](#), [961f](#)
- Food fear, [569](#), [570](#), [625](#)
- Foot dorsiflexion, testing, [877](#), [877f](#)
- Forced expiratory time, [466](#)
- Fordyce spots, [434t](#)
- Forefoot abnormalities, [814](#)
- Foreign body in eye, [378](#)
 - everting upper eyelid to search for, [378–379](#), [378f](#), [379f](#)
- Fornix, [356](#)
- Fovea, [358](#), [358f](#)
- Fracture
 - Colles, [777](#)
 - hip, [795](#), [819](#)
 - occult scaphoid, [777](#)
 - osteoporosis and, [819](#)
- Fractured rib identification, [466](#)
- Fracture Risk Assessment (FRAX®) calculator, [820](#)
- Frailty, in older adult, [1139–1140](#)
- Framing effect, [145b](#)
- Frank breech baby, [952](#)
- Fremitus, [456](#), [456f](#)

- Frequency, [630](#)Friction rubs, [636](#), [670t](#)
 - pericardial, [556t](#)
- Frontal plagiocephaly, [1066t](#)
- Frontal sinus, [399](#), [400f](#), [410](#), [410f](#)
- Frontotemporal dementia, [264](#), [266b](#)
- Frozen shoulder, [831t](#)
- Functional incontinence, [667t](#)
- Fundus, eye, [358](#), [358f](#)
 - light-colored spots in, [394t](#)
 - red spots and streaks in, [393t](#)
 - structure of, [377f](#)
- Fundus of uterus, [699](#), [700f](#)
- Funnel chest, [481t](#)
- Furuncles, [310t](#)
- *Fusobacterium necrophorum* pharyngitis, [422](#)

G

- Gail model, [606](#), [606b](#)
- Gait, [794](#)
 - abnormalities of, [911t](#)
 - examination in children, [1032](#)
 - in general survey, [217](#)
 - inspection of, [794–795](#)
 - width of the base, [795](#), [795f](#)
 - normal, [795](#)
 - stance phase, [794](#), [794f](#)
 - swing phase, [795](#)
 - tandem, [880](#), [880f](#)
- Galactorrhea, [596](#), [602](#)
- Galeazzi sign, [985](#)
- Gallbladder, [614f](#), [615](#)
- Gallup Daily Tracking Survey, [11b](#)
- Gamer's thumb, [781](#)
- Ganglion, [834t](#)
- Gangrene, [569](#)
- Gaseous distention, [669t](#)

- Gastric cancer, 654t–655t
- Gastrocnemius, 814
- Gastroesophageal reflux disease (GERD), 476t, 621–622, 654t–655t
 - alarm symptoms, 622
 - chest pain in, 478t–479t
- Gaze
 - conjugate, 1009
 - dysconjugate, 371, 389t
- Gel phenomenon, 751
- Gender expression, 91b
- Gender identity, 91b
- Gender nonbinary/genderqueer, 92b
- General appearance, 215–217, 506
- Generalized lymphadenopathy, 345
- General survey, 215
 - apparent state of health, 215
 - body and breath odors, 216–217
 - clothing, 216
 - facial expression, 216
 - height and weight, 217–220
 - key components of, 214
 - level of consciousness, 215
 - motor activity, 217
 - patient's appearance in, 215
 - personal hygiene and grooming, 216
 - in physical examination, 126
 - posture and gait, 217
 - skin color and lesions, 216
 - state of discomfort or distress, 215–216
- Genital herpes, 691t, 719t
- Genital warts, 691t, 731
- Genu valgum, 804
- Genu varum, 804
- Geographic tongue, 438t, 1017
- GERD. *See* Gastroesophageal reflux disease (GERD)
- Geriatric Depression Scale, 273t, 1161
- Gestational age, 948, 949b, 950f

- Giant-cell arteritis, [362](#), [916t–917t](#)
- Gingiva, [419](#), [419f](#), [420f](#). *See also* Throat and oral cavity
- Gingival hyperplasia, [436t](#)
- Gingival margin, [419](#), [419f](#)
- Gingival sulcus, [419](#)
- Gingivitis, [422](#), [425](#), [436t](#)
- Glans, [677](#), [677f](#), [683](#)
- Glasgow Coma Scale, [929t](#)
- Glass thermometers, [231](#)
- Glaucoma
 - narrow-angle, [370](#)
 - open-angle, [370](#), [375](#), [381](#)
 - screening for, [381](#)
- Glaucomatous cupping, [391t](#)
- Glenohumeral joint, [760](#), [760f](#)
 - synovitis, [765](#)
- Globus sensation, [625](#)
- Gluteus maximus, [793](#), [793f](#)
- Gluteus medius, [793](#)
- Gluteus minimus, [793](#)
- Goiter, [342](#), [346](#), [346f](#)
 - retrosternal, [347](#)
- Golfer's elbow, [772](#)
- Gonadotropin-releasing hormone (GRH), [679](#)
- Goniometer, [816](#)
- Gonococcal arthritis, [750](#)
- Gonococcal tenosynovitis, [777](#)
- Gonococcal urethritis, [683](#)
- Gonorrhea, screening for, [180–181](#)
- Gout, chronic tophaceous, [824t–825t](#), [833t](#)
- Gouty arthritis, [824t–825t](#)
- Gower sign, [1032](#)
- Grading of Recommendations, Assessment, Development, and Evaluation (GRADE), [163–164](#)
- Greater pelvis, [700](#)
- Greater trochanter, [792](#), [792f](#), [794](#), [796](#)
- Greater trochanteric pain syndrome, [796](#)

- Greater tubercle, 764, 764f
- Great saphenous vein, 565, 565f
- Great vessels of neck, 338, 338f
- Groin, 678–679, 679f
- Groin hernias, 695t
 - examination for, 685–687
 - incarcerated, 687
 - strangulated, 687
- Groin strain, test for, 800, 800f
- Groin tenderness, 796
- Grooming
 - in general survey, 216
 - in mental status examination, 253
- Gross hematuria, 631
- Growth charts, for children, 953
- Guarding, 638, 638b
- Guided questions, 45–47, 45b, 45f
- Guidelines, 162
 - GRADE, 163–164
 - USPSTF approach, 162–163, 162b, 163b
- Guillain–Barré syndrome, 855
- Gums, inspection of, 425
- Gynecomastia, 595, 604, 1049

H

- Habit tic deformity, 325t
- *Haemophilus Influenzae* type b, 1078t
- Hair, 282. *See also* Hair loss
 - examination technique
 - hair loss or hair thinning, 297–298, 298f
 - hair pull test, 298, 298f
 - tug test, 298, 298f
 - health history, 284–285
 - types of, 283
- Hair cells, 398
- Hair loss, 285, 297–298, 298f, 322t–324t

- female pattern, 322t
- focal, 323t
- generalized/diffuse, 322t
- male pattern, 322t
- Hair pull test, 298, 298f, 322t
- Hair shaft disorders, 324t
 - with alternating bands, 324t
- Halitosis, 1018. *See* Malodorous breath
- Hallucinations, 258b
- Hallux valgus, 836t
- Hammer toe, 837t
- Hamstring muscles, 793, 802, 802f
- Hand grip strength, testing for, 781, 781f
- Hand hygiene, 121, 121f
 - CDC recommendations for, 122b
- Handle of malleus, 397, 397f, 406, 406f
- Hands
 - osteoarthritis, 833t
 - swellings and deformities of, 834t
- Harlequin dyschromia, 957
- Hawkins impingement sign, 769b
- HBPM. *See* Home blood pressure monitoring (HBPM)
- Head
 - anatomy and physiology, 335–337, 337f
 - anterior view, 336f
 - right lateral view, 336f
 - examination techniques, 343
 - hair, 343
 - scalp, 343
 - skin, 343
 - skull, 343
 - health history, 341–342
 - physical examination, 126, 342
- Head to toe, physical examination of
 - abdomen, 128
 - anterior thorax and lungs, 127
 - back, 127

- breasts and axillae, 127
- cardiovascular system, 127–128
- general survey, 126
- head, eyes, ears, nose, throat, 126–127
- lower extremities, 128
- neck, 127
- nervous system, 128–129
- posterior thorax and lungs, 127
- rectal and genital examinations, 129
- skin, 126
- vital signs, 126
- Headache, 852
 - associated symptoms, 853
 - brain tumor and, 914t–915t
 - chronic daily, 912t
 - cluster, 912t–913t
 - from eye disorders, 914t–915t
 - in health history, 852–855
 - meningitis and, 914t–915t
 - migraine, 853, 912t–913t
 - postconcussion, 916t–917t
 - primary, 852, 912t–913t
 - secondary, 852, 914t–917t
 - from sinusitis, 914t–915t
 - subarachnoid hemorrhage and, 853
 - tension, 853, 855, 912t–913t
 - thunderclap, 854, 914t–915t
 - unilateral, 855
 - warning signs, 854b
- Head bobbing, in infants, 971
- Health care, disparities in, 17
 - cultural humility, 21–23, 21b, 23b
 - racism and bias, 19–20, 20b–21b
 - social determinants of health, 18–19, 18f, 19b
- Health history, 77–78, 211. *See also specific entries*
 - components of, 80–81, 80b, 81b
 - chief complaint, 81–82

- family history, 90–91
- history of present illness, 82–84
- initial information, 81
- past medical history, 88–90
- personal and social history, 90–100
- review of systems, 101–103
- comprehensive, 78–79, 79b
- documentation of, 103, 103b–106b
- fatigue in, 212
- fever and shaking chills in, 212
- focused/problem-oriented, 78
- kinds of, 78
- night sweats in, 212
- pain in, 214
- patient assessment and, 78–79
 - comprehensive vs. focused, 78–79, 79b
- subjective vs. objective data in, 79–80
- in various clinical care sites, 106
 - ambulatory care clinic, 106
 - emergency care, 106–107, 107f
 - home, 108
 - intensive care unit, 107
 - nursing home, 107
- weakness in, 212
- weight changes in, 212–213
- Health maintenance and screening, 160–161
 - behavioral counseling, 166
 - motivational interviewing, 168, 168b
 - transtheoretical model for behavioral change, 166, 167b, 167f
 - counseling guidelines for adults, 172
 - healthful diet, 174–175, 175b
 - physical activity, 175
 - screening and, 176–177
 - weight loss, 172–173, 173b
 - guideline recommendations, 162
 - GRADE, 163–164
 - USPSTF approach, 162–163, 162b, 163b

- immunizations, 168–169
 - guidelines for adults, 183
 - hepatitis A vaccine, 187
 - hepatitis B vaccine, 188
 - herpes zoster vaccine, 186
 - human papillomavirus vaccine, 187
 - influenza vaccine, 183–184, 184b
 - pneumococcal vaccine, 184–185, 185b
 - tetanus, diphtheria, pertussis vaccine, 186–187
 - varicella vaccine, 186
- screening
 - basic approach to, 164–166
 - benefits and harms of, 165b
 - biases with studies evaluating, 166b
 - criteria for, 164b
 - evidence pyramid, 165f
 - guidelines for adults, 169
 - for IPV and abuse, 171–172, 171b
 - for substance use disorders, 170–171, 170b
 - for unhealthy alcohol use, 176–177, 177b
 - for unhealthy weight and diabetes mellitus, 169–170, 169b, 170b
- Health promotion and counseling, 236
 - abdominal aortic aneurysm, 582
 - for adolescents, 1060–1061, 1061b
 - blood pressure and dietary sodium, 237–238
 - breast cancer, 605–609
 - cardiovascular disease, 530–539
 - cervical cancer, 716–718
 - colorectal cancer, 652–653
 - fall prevention, 823
 - glaucoma, screening for, 381
 - hearing loss, screening for, 412
 - hypertension, screening for, 236–237
 - for infants, 994, 994b
 - latent tuberculosis, 468–469
 - low back pain, 818
 - lung cancer, 467–468

- menopause and hormone replacement therapy, 718
- obstructive sleep apnea, 469–471
- oral and pharyngeal cancer, 428–429
- oral health, 428
- osteoporosis, 819–823
- ovarian cancer, 718
- in pregnancy, 1105b–1106b, 1106–1115
- prostate cancer, 737–739
- testicular cancer, 689–690
- UV-related eye injuries, 381
- viral hepatitis, 649–651
- visual impairment, 380–381
- Hearing loss, 400–401, 407, 412
 - causes of, 412
 - in children, 1013–1014
 - conductive, 398, 401, 408, 417t, 1013
 - congenital, 400
 - medications and, 401
 - patterns of, 417t
 - screening for, 412
 - sensorineural, 398, 401, 408, 417t, 1014
 - tuning fork tests, 407–408, 408f
 - whispered voice test, 406, 407b
- Hearing pathways, 398, 398f
 - conductive phase, 398
 - sensorineural phase, 398
- Heart
 - apex of, 490
 - base of, 490
 - conduction system, 497–498, 498f
 - surface projections of, 489–490, 489f
- Heartburn, 622
- Heart, examination of, 513–527
 - auscultation, 520
 - auscultatory areas on chest wall, 521f
 - auscultatory sounds, 522b
 - continuous murmurs, 526b

- diastolic murmurs, 523, 525, 525b
- heart murmurs identification, 523, 523b
- intensity and grade, 526, 527b
- location of maximal intensity and radiation, 527
- pattern of, 521–522
- pitch of murmur, 527
- quality of murmur, 527
- radiation of heart sounds and murmurs, 521f
- shape of murmur, 526, 526b
- systole and diastole, identification of, 520–521
- systolic murmurs, 523, 525, 525b
- timing of murmur, 523, 524f, 525b, 526b
- use of stethoscope, 520b
- inspection, 515, 515f
- location and timing of cardiac findings, 513–515, 515f
- palpation of chest wall, 516
 - aortic outflow tract area, 520
 - apical impulse and PMI, 517–519, 517f, 518f
 - heaves, 516
 - palpable S₁ and S₂, 516
 - palpable S₃ and S₄, 516–517
 - pulmonary artery area, 519
 - systolic impulse of right ventricular, 519, 519f
 - thrills, 516
- patient positioning, 513, 514b
- Heart failure, 498
 - left-sided, 472t–473t, 485t
 - with preserved EF, 498
 - with reduced EF, 498
- Heart-healthy diet, 174
- Heart murmurs, 496–497, 501. *See also* Murmur(s)
 - in adolescents, 1050b
 - in children, 1021–1023, 1022b
 - congenital, 1073t–1075t
 - in infants, 976–978
 - benign murmurs, 976b
 - pathologic murmurs, 976b, 978, 978b

- in older adults, 1128
- right-sided, 527
- Heart rate
 - in children, 1007, 1007b
 - examination of, 229, 229f
 - of infants, 954–955, 955b
 - measurement of, 506–507
- Heart rhythms, 540t
 - in children, 975, 975b
 - irregular, 541t
- Heart sounds, 493
 - extra
 - in diastole, 551t
 - in systole, 550t
 - first, 494
 - variations in, 548t
 - fourth, 495, 495f
 - in infants, 976, 976f
 - second, 494
 - variations in, 549t
 - splitting of, 495–496, 496f
 - third, 495, 495f
- Heberden nodes, 776, 778, 778f, 833t
- Heel-to-shin test, 879, 879f
- Height
 - in general survey, 217–220
 - measurement of, 218, 218f, 219b
- Helix, 396, 396f
- Hematemesis, 403, 624
- Hematochezia, 627, 663t, 731
- Hematuria, 618, 631, 730
 - gross, 631
 - microscopic, 631
- Hemiparesis, 870
- Hemoptysis, 403, 451
- Hemorrhoids, 627, 733
 - external, 741t

- internal, 741t
- Hepatic bruit, 670t
- Hepatitis A virus (HAV), 187, 649–650
- Hepatitis B virus (HBV), 650
 - vaccine, 122, 188
- Hepatitis C virus (HCV), 651
- Hepatomegaly, 1050
 - in children, 1024
- Herald patch of pityriasis rosea, 308t
- Herd immunity, 169
- Hereditary hemorrhagic telangiectasia, 431t
- Hernia
 - epigastric, 668t
 - femoral, 678, 686, 695t
 - groin, 685–687, 695t
 - incisional, 668t
 - in infant, 982
 - inguinal, 679, 686, 686f, 695t, 715, 796
 - scrotal, 692t
 - umbilical, 668t, 980
 - ventral, 648–649, 668t
- Herpes simplex virus vesicles, 309t, 430t
- Herpes zoster, 309t
 - vaccine, 186
- Herpetic stomatitis, 1069t
- Hertel exophthalmometer, 377
- Hidradenitis suppurativa, 290, 603
- Hinge joints, 747, 747f
- Hip flexion deformity, test for, 800, 800f
- Hip fracture, 795, 819
- Hip joint, 791
 - anatomy of, 792–794
 - abductor muscle group, 793, 793f
 - adductor muscle group, 793, 793f
 - articular capsule, 794
 - bony structures, 792, 792f
 - bursae, 794

- extensor muscle group, 793, 793f
- flexor muscle group, 792, 793f
- examination, 794–800
- groin strain, test for, 800, 800f
- hip flexion deformity, test for, 800, 800f
- inspection, 794–795, 794f
- pain from, 750
- palpation, 795–797
 - anterior landmarks, 795–796
 - inguinal ligament, 796, 796f
 - ischiogluteal bursa, 797, 797f
 - posterior landmarks, 796
 - trochanteric bursa, 797, 797f
- range of motion of, 797–799, 797b–798b
 - abduction, 798–799, 799f
 - adduction, 799, 799f
 - extension, 798
 - external and internal rotation, 799, 799f
 - flexion, 798, 798f
- Hippias, 374b
- Hirsutism, 343
- History of present illness (HPI), 80b, 81–87, 194
 - attributes of symptoms, 82b–83b
 - documentation, 84
 - additional pertinent information, 87–88, 87b
 - elaboration of chief complaint and chronology of events, 85, 85b
 - framework for, 83b
 - opening statement, 85, 85b
 - pertinent positives and negatives in, 86–87, 86b
 - gathering information, 81–82
 - mnemonics for characterizing chief complaint, 83b
 - templates for documentation of, 109t–110t
- Hives, 289, 289f
- Hoarseness, 423
- Hoffa's fat pad, 803
- Homan sign, 578
- Home blood pressure monitoring (HBPM), 227–228, 228b, 229b

- Homonymous hemianopsia, 367, 367f, 863
- Hooking technique, 641, 641f
- Hoover sign, 971
- Hordeolum, 386t
- Hormone replacement therapy (HRT), 718
- Hormone therapy, in colorectal cancer, 652
- Horner syndrome, 388t, 863
- Housemaid's knee, 804
- Human immunodeficiency virus (HIV), 180, 180b
 - counseling for prevention of, 181–183
 - screening for, 180, 181b
- Human papillomavirus (HPV) infection, 429
- Humeroulnar joint, 771, 771f
- Humerus, 760, 760f
 - anterior dislocation of, 831t
- Humiliation, Afraid, Rape, Kick (HARK), 172
- Humphrey visual field, 366
- Hurt, Insult, Threaten Scream (HITS), 72
 - Extended-HITS (E-HITS), 172
- Hutchinson teeth, in congenital syphilis, 437t
- Hydrocele, 678, 685, 687, 692t
 - in infant, 982, 982f
- Hydrocephalus, 343, 1066t
- Hymen, 697f, 698
 - in newborns and infants, 982, 983f
 - in prepubertal and adolescent females, 1028, 1028b–1029b
- Hyoid bone, 339, 339f
- Hyperactive reflexes, 886
- Hyperglobus, 368
- Hyperopia (farsightedness), 362, 365, 365f, 375
- Hyperpnea, 480t
- Hyperpyrexia, 230
- Hypertension, 236–237, 536. *See also* Blood pressure
 - in children, 1006–1007, 1062t
 - defined, 536
 - dietary changes in, 238t
 - epidemiology, 236–237

- primary, 236, 536
- screening for, 237
- secondary, 236–237, 536
- Hyperthyroidism, 342, 349
 - hair in, 343
 - symptoms and signs of, 351t
- Hypertrophic cardiomyopathy, 542t–543t
 - murmur of, 529
- Hypertrophic obstructive cardiomyopathy, 528
- Hypertropia, 368
- Hyperventilation, 480t
- Hyperventilation syndrome, 480t
- Hyphema, 362
- Hypoactive reflexes, 886
- Hypocapnia due to hyperventilation, 544t–545t
- Hypoglobus, 368
- Hypoglossal nerve, 425, 425f
- Hypoglycemia, 544t–545t
- Hypospadias, 683, 692t, 981, 1077t
- Hypothalamus, 843
- Hypothenar atrophy, 777, 869f
- Hypothermia, 212, 230
- Hypotheticodeductive system (System 2 thinking), 136
- Hypothyroidism, 342, 349
 - congenital, 1067t
 - hair in, 343
 - symptoms and signs of, 351t
- Hypotonia, 987, 987f
- Hypotropia, 368

I

- Icterus. *See* Jaundice
- Ileocecal valve, 615
- Iliac crest, 613, 613f, 786, 786f, 792, 792f, 795
- Iliac spine
 - anterior-superior, 795

- posterior-superior, 796
- Iliac tubercle, 792, 792f, 795
- Iliofemoral thrombosis, 578
- Iliopsoas, 792, 793f
- Iliopsoas tightness, 800
- Ilium, 792
- Illicit drug use
 - history, 94
 - screening for, 267
- Illness, 3
 - FIFE mnemonic, 13–14, 14b
 - patient's emotional cues, 13, 14b
 - patient's perspective on, 13, 13b
- Illness script, 142–143, 142b
- Illusions, 258b
- Immune globulin, in hepatitis A, 650
- Immunizations, 168–169
 - childhood, 940
 - guidelines for adults, 183
 - hepatitis A vaccine, 187
 - hepatitis B vaccine, 188
 - herpes zoster vaccine, 186
 - human papillomavirus vaccine, 187
 - influenza vaccine, 183–184, 184b
 - pneumococcal vaccine, 184–185, 185b
 - tetanus, diphtheria, pertussis vaccine, 186–187
 - varicella vaccine, 186
- Impetigo, 1063t
- Impingement syndrome, 830t
- Implicit bias, 19
- Incisional hernia, 668t
- Incus, 397, 397f
- Indigestion, 624
- Infant periodicity schedule, 994
- Infants, 8, 942
 - cries, 969, 1070t
 - dehydration in, 958

- developmental delay in, 992–993, 993b
- developmental milestones, 944b
- development surveillance
 - cognitive development, 945
 - language development, 944b, 945
 - physical development, 943–945, 943f, 944b, 945f
 - social and emotional development, 944b, 945
- diagnostic facies in, 1067t–1068t
- examination techniques
 - abdomen, 979–981
 - blood pressure, 954, 954f
 - breasts, 979
 - capillary refill time, 956
 - ears, 967
 - eyes, 964–967
 - female genitalia, 982, 983f
 - head, 961–964
 - head circumference, 953–954, 953f
 - heart, 973–979
 - length measurement, 953, 953f
 - male genitalia, 981–982, 982f
 - mouth, 968, 968f
 - musculoskeletal system, 983–986
 - neck, 969, 969f
 - nervous system, 986–993
 - nose and sinuses, 967
 - pharynx, 968–969
 - pulse rate, 954–955, 955b
 - rectum and anus, 983
 - respiratory rate, 955
 - skin, 956–958
 - somatic growth, 952–953
 - teeth, 968
 - temperature, 955–956
 - thorax and lungs, 970–973
 - tongue, 968
 - weight, 953

- head, abnormalities of, 1066t
- health promotion and counseling, 994, 994b
- health supervision visits, 994, 994b, 994f
- with hypotonia, 987, 987f
- physical examination, 947–948, 947f, 948f
 - distraction and play method, use of, 948
 - parent–infant interactions in, 948
 - tips for, 947b
- postterm, 949
- preterm, 949, 951
- recording findings, 993–994
- skin rashes and skin findings in, 1063t
- Infectious mononucleosis, 1050
- Inferior mesenteric artery, 563f, 564
- Inferior turbinate, 399, 399f
- Inferior vena cava, 489, 492f, 564
- Inflammatory bowel disease (IBD), 652, 660t
- Influenza vaccine, 183–184
 - 2019 CDC influenza vaccine recommendations, 184b
 - flu shots, 183, 184
 - nasal spray vaccine, 184
- Information gathering, in clinical encounter, 12, 12b, 12f
- Informed consent, 53–54
- Infrapatellar bursa, 803
- Infrapatellar fat pad, 803
- Infrapatellar space, 803, 803f
- Infraspinal, 761, 761f, 765
 - atrophy, 763
- Ingrown toenail, 837t
- Inguinal canal, 678, 679f
- Inguinal hernias, 695t, 796
 - direct, 679, 686
 - examination for, 686, 686f
 - indirect, 679, 686, 715
- Inguinal ligament, 613, 613f, 678, 679f, 796, 796f
- Insect bites, 309t, 1065t
- Insight, in mental status examination, 258

- Inspection, 122, 124b
 - abdomen, 634–635, 634f
 - ankle and foot joints, 812
 - arm, 571
 - axilla, 603
 - breast, 598–599, 598f–600f
 - cervix, 710–711, 710f
 - conjunctiva, 369, 369f
 - cornea, 369, 369f
 - elbow joint, 772
 - gait, 794–795
 - heart, 515, 515f
 - hip joint, 794–795, 794f
 - knee joint, 804
 - legs, 574–575, 574f, 575f
 - lens, 369, 369f
 - mouth, 425
 - musculoskeletal system, 755
 - nasal cavity, 409, 409f
 - nipple, 598–599
 - optic disc and retina, 375, 375b–377b
 - pupils, 370–371
 - shoulder joint, 762–763, 763f
 - thyroid gland, 346
 - tongue, 425–426, 425f
 - trachea, 345, 345f
 - tympanic membrane, 406, 406f
 - vagina, 711
 - vertebral spine, 786, 787f
 - wrist and hand joints, 776–777
- Institute of Medicine (IOM), 237
- Institutional bias, 19
- Instrumental activities of daily living (IADLs), 107, 1137
- Intensive care unit, health history taking in, 107
- Intercarpal joint, 773, 774f
- Intercostal tenderness, 455
- Intercostobrachial nerve, 594

- Interdental papillae, 419, 419f
- Interferon-gamma release assay (IGRA) blood test, 469
- Intermittent claudication, 568
- Internal elastic laminae, 562
- Internal hemorrhoids, 741t
- Internal inguinal ring, 678, 679f
- Internal jugular vein, 338, 338f, 507, 507f, 508
- Internal pterygoid, 757, 757f
- Internal rotation lag test, 770b
- International Agency for Research on Cancer, on UV-emitting tanning devices, 302
- International Association for the Study of Pain, 232
- Interosseous atrophy, 868, 868f
- Interprofessional communication, 59–60, 59f, 60b
- Interstitial lung diseases, diffuse, 472t–473t
- Intervertebral discs, 784
- Intervertebral foramen, 783, 784f
- Interviewing process, 43, 43f. *See also* Interviewing, skilled
- Interviewing, skilled, 44, 44b
 - active or attentive listening, 44–45
 - empathic responses, 47–48
 - empowering the patient, 49, 49b
 - guided questioning, 45–47, 45b, 45f
 - nonverbal communication, 52, 52f
 - partnering, 48
 - reassurance, 49–50
 - summarization, 48
 - transitions, 48
 - validation, 48–49
 - verbal communication, 50–51
- Intima
 - artery, 561–562, 561f
 - venous, 564
- Intimate partner violence (IPV)
 - definition of, 171–172
 - screening for, 172
 - statistics about, 171b

- USPSTF on, 171–172
- Intracranial pressure, 961
- Intradermal nevi, 316t
- Intraductal papilloma, 603, 603f
- Intrahepatic jaundice, 628
- Introitus, 697, 697f
- Intuitive system (System 1 thinking), 136
- Involuntary guarding, 637
- Iris, 355f, 356, 356f
 - inspection of, 370, 370f
- Irritable bowel syndrome (IBS), 659t, 662t
 - diagnostic criteria for, 623
- Ischial bursa, 794
- Ischial tuberosity, 794
- Ischiogluteal bursa, 797, 797f
- Ischium, 792
- Isolated clinic hypertension. *See* White coat hypertension
- Isometric handgrip, 529
- Isthmus, 699, 700f

J

- Jaundice, 283, 628
 - extrahepatic, 628
 - intrahepatic, 628
 - mechanisms of, 628b
 - in newborn, 957–958, 958f, 959b
 - painless, 629
- Joint capsule, 746, 746f
- Joint pain, 749–752
 - acute, 750
 - age and, 748
 - assessment of, tips for, 749b
 - constitutional symptoms, 752
 - and inflammation, 751
 - inflammatory causes of, 750
 - limitation in movement and stiffness, 751

- location, 749–750
 - monoarticular, 749
 - oligoarticular (pauciarticular), 749
 - polyarticular, 749
- onset and timing, 750–751
- periarticular, 751
- quality, 750
- remitting/exacerbating factors, 751
- severity, 750
- Joints, 745
 - cartilaginous, 745b, 747, 747f
 - fibrous, 745b, 748, 748f
 - inspection, 755
 - palpation, 755
 - range of motion, 756
 - signs of inflammation, assessment of, 755b
 - synovial, 745–747, 745b
 - types of, 745b
 - of wrist and hand, 773, 774, 774f
- Joint symmetry, 755
- Judgment, in mental status examination, 258
- Jugular veins, 499, 507–508, 507f
 - examination of, 348
- Jugular venous distention, 348
- Jugular venous pressure (JVP), 499, 507–510
 - elevated, 510
 - fluctuations of, 508
 - identification of, 507–508, 507f
 - measurement of, 508–509, 508f, 509b, 510f
 - and volume status, 510
- Jugular venous pulsations, 500, 500f
 - and carotid pulsations, 509b
- JVP. *See* Jugular venous pressure (JVP)

K

- Kaposi sarcoma (KS), in AIDS, 433t

- Kappa score, 203–205, 204b, 204f
- Kayser–Fleischer ring, 387t
- Keloid, 310t, 312t, 414t
- Kendall test, 800, 800f
- Keratotic scale, 313t
- Kernig sign, 1019
- Kidney pain, 631
- Kidneys, 616, 616f
 - examination of, 644
 - percussion, 644, 644f
- Knee joint, 800
 - anatomy of, 800–803
 - bony landmarks, 801, 801f
 - bursae, 803
 - menisci and ligaments, 802–803, 802f
 - muscle groups, 802, 802f
 - effusion of, 806, 806f
 - balloon sign, 810, 810f
 - balloting patella, 810, 810f
 - bulge sign, 809, 809f–810f
 - tests for, 809–810
 - examination, 803–810
 - inspection, 804
 - palpation, 804–806, 805f, 806f
 - range of motion, 807, 807b
 - special maneuvers, 807–809
- Knock-knee pattern, in childhood, 1030, 1030f
- Koplik spots, 434t
- Korotkoff sounds, 225–226, 225f, 507, 512, 529
 - in children, 1006

L

- Labial frenulum, 419, 420f
- Labial mucosa of lips, 419, 420f
- Labia majora, 697, 697f
- Labia minora, 697, 697f
- Labrum, 760b
- Lachman test, 809, 809b
- Lacrimal apparatus
 - and drainage system, 357, 357f
 - inspection of, 369
- Lacrimal gland, 357, 357f
- Lacrimal puncta, 357
- Lacrimal sac, 357, 357f
- Lactiferous ducts, 592
- Lactose intolerance, 661t
- Ladder pattern for percussion and auscultation, 459, 459f, 465
- Lagophthalmos, 369
- Lamina, vertebra, 783, 784f
- Language, in mental status examination, 253–254
- Lanugo, 956
- Large for gestational age (LGA), 951, 951b, 952f
- Laryngitis, 476t
- Last menstrual period (LMP), 702
- Latent tuberculosis. *See* Tuberculosis, latent
- Lateral collateral ligament (LCL), 803, 808b
- Lateral epicondyle, 801, 801f
- Lateral epicondylitis, 772, 773, 832t
- Lateral femoral condyle, 805
- Lateral joint compartment, knee, 805
- Lateral malleolus, 811, 813
- Lateral meniscus, 801f, 802, 805, 807b
- Lateral tibial plateau, 805
- Latissimus dorsi, 785, 785f
- Lazy eye, 1009
- Lead poisoning, 425

- Lead-time bias, 166b
- Left ventricle (LV), 489f, 490
 - failure, 477t
 - hypertrophy, 490
- Legal blindness, 366
- Leg length, measuring of, 816, 816f
- Legs, examination of, 574–578
 - inspection, 574–575, 574f, 575f
 - palpation, 575–578, 577b
- Length-time bias, 166b
- Lens, 357, 357f
 - inspection of, 369, 369f
 - opacities of, 387t
- Leopold maneuvers, 1102–1104, 1102f–1104f
- Lesbian, gay, bisexual, transgender, and queer (LGBTQ), 1045–1046
- Lesions, skin, 285, 286
 - color, 290–291
 - configuration, 290
 - distribution, 290
 - number, 290
 - primary lesions, 286–290, 306t–311t
 - bulla, 289, 289f, 309t
 - macule, 287, 287f
 - nodule, 288, 288f
 - papule, 287, 287f
 - patch, 287, 287f
 - plaque, 288, 288f
 - pustule, 288, 288f
 - vesicle, 289, 289f
 - wheal, 289, 289f
 - size, 290
 - texture, 290
- Lethargy, 253b
- Leukoplakia, 425, 435t, 439t
- Levator palpebrae superioris, 356, 357f
- Level of consciousness, 252, 253b
 - alertness, 253b

- coma, 253b
- lethargy, 253b
- in mental status examination, 252
- obtundation, 253b
- stupor, 253b
- Levine sign, 452
- Lewy body disease, 264, 266b
- Lhermitte sign, 827t
- Lichen planus, 290
- Lid lag, 371, 372f
- Lid retraction, 385t
- Lift-off test, 770b
- Ligamentous laxity, 756
- Ligaments, 748
- Lightheadedness, 855–856
- Lighting, for physical examination, 115–116
- Light reaction, 359, 359f
- Likelihood ratio (LR), 199–200, 200b
 - interpretation of, 200b
 - for negative test, 199
 - for positive test, 199
- Limbus, 356, 357f
- Linea nigra, 1084
- Lingual frenulum, 421, 421f
- Lipomas, 311t, 312t, 668t
- Lips, 419, 419f
 - abnormalities of, 430t–431t
 - inspection of, 424, 424f
- Liver, 614f, 615
 - dullness, 639, 639f
 - enlargement, 673t
 - examination of, 638–641
 - firmness/hardness of, 640
 - palpation, 640–641
 - hooking technique, 641, 641f
 - percussion, 639, 639f
 - size estimation, 639, 639f

- variations in shape, 673t
- Liver disease, risk factors for, 629b
- Lobar pneumonia, 482t, 485t
- Lobes
 - breast, 592
 - lung, 445–446, 445f, 446f
- Lobule
 - ear, 396, 396f
 - mammary gland, 592, 592f
- Longitudinal arch, 811, 811f
- Long thoracic nerve, 594
- Lordosis, 795
- Low back pain, 752–753, 818
 - chronic back stiffness, 829t
 - lumbar spinal stenosis, 829t
 - mechanical, 828t
 - midline, 752–753
 - nocturnal, 829t
 - nonspecific, 752
 - pain referred from abdomen or pelvis, 829t
 - prevalence of, 818
 - radicular, 828t
 - red flags for, 753b
 - treatment for, 818
 - yellow flags, 818
- Low-density lipoproteins (LDLs), 562
- Low-dose computed tomography (LDCT), for lung cancer screening, 468
- Lower extremities, in physical examination, 128
- Lumbar spinal stenosis, 829t
- Lumbosacral junction, 785
- Lung, 445–447, 445f
 - abscess, 476t
 - excursion, 456
 - lobes, 445–446, 445f, 446f
 - in physical examination, 127
- Lung cancer, 477t
 - epidemiology, 467–468

- prevention, 468
- screening, 468
- Lunula, 283, 283f
- Luteinizing hormone (LH), 679
- Lymphadenopathy, 1018
 - in children, 1071t
- Lymphadenopathy, 567, 573
- Lymphangitis, acute, 586t–587t
- Lymphatic system, 565–566
 - lymphatic plexuses, 565
 - lymph nodes of arm, 566, 566f
 - superficial inguinal lymph nodes, 566, 566f
- Lymphedema, 567, 583t
- Lymph fluid, 566
- Lymph nodes, 566
 - of arm, 566, 566f
 - of head and neck, 340–341, 340f, 342
 - anterior superficial cervical, 340f, 341, 344
 - deep cervical, 340f, 341, 344
 - examination of, 343–345, 344f
 - occipital, 340f, 341
 - posterior auricular, 340, 340f, 344
 - posterior cervical, 340f, 341, 344
 - preauricular, 340, 340f, 344, 344f
 - submandibular, 340, 340f, 343
 - submental, 340, 340f, 343
 - supraclavicular, 340f, 341, 344, 344f
 - tonsillar (jugulodigastric), 340, 340f, 344
 - inguinal, 566
 - preauricular, 566
 - superficial, 566, 566f

M

- Macrocephaly, 954, 962
- Macular degeneration, 377
- Macular degeneration, age-related, 381

- Macule, [287](#), [287f](#), [306t](#)
- Magnetic resonance imaging (MRI), breast, [607](#)
- Major depressive disorder (MDD), [247](#), [249](#)
- Malabsorption syndrome, [661t](#)
- Male breast
 - anatomy, [595](#)
 - cancer, [609](#)
 - examination of, [604](#)
- Male condoms, use of, [182–183](#)
- Male genitalia, [677](#)
 - anatomy and physiology
 - genitalia, [677–678](#), [677f](#)
 - groin, [678–679](#), [679f](#)
 - lymphatics, [679](#)
 - male sexual development and function, [679–680](#)
 - examination techniques, [682](#)
 - groin hernias, [685–687](#)
 - penis, [682–683](#), [683f](#)
 - scrotum and scrotal contents, [684–685](#), [685f](#)
 - testicular self-examination, [688](#), [688b](#)
 - health history, [680](#)
 - penile discharge or lesions, [680–681](#)
 - sexually transmitted infections, [681](#)
 - swelling/pain in scrotum/on testicles, [681](#)
 - health promotion and counseling, [689](#)
 - testicular cancer, [689–690](#)
 - physical examination, [682](#)
 - recording findings, [689](#)
 - sexually transmitted infections of, [691t](#)
- Malleus, [397](#), [397f](#)
- Malnutrition, in health history, [213](#)
- Malodorous breath, [423](#)
- Mammary duct ectasia, [601](#)
- Mammography, [607](#), [607b](#)
- Mandible, [335](#), [336f](#)
- Marcus Gunn pupil, [379](#)
- Marginal gingivitis, [436t](#)

- Masked hypertension, [227](#)
- Masses
 - abdominal, [637](#)
 - in children, [1024](#)
 - in infants, [981](#)
 - abdominal wall, [649](#)
 - breast, [596](#), [610t](#)
 - neck, [342](#), [345](#)
- Masseters, [757](#), [757f](#), [758](#)
- Massive hemoptysis, [451](#)
- Massive pulmonary embolism, [544t–545t](#)
- Mastalgia, [595](#)
- Mastectomy, examination after, [604–605](#)
- Mastodynia, [595](#)
- Mastoiditis, acute, [404](#), [1012](#)
- Mastoid process, [397](#), [397f](#)
- Maudsley test, [773](#)
- Maxillary sinus, [399](#), [400f](#), [410](#), [410f](#)
- McBurney point, [647](#), [647f](#), [672t](#)
- McGill Pain Questionnaire, [235](#)
- McMurray test, [807b](#)
- Measles, [1078t](#)
- Meatus, [399](#)
- Mechanical neck pain, [827t](#)
- Media, artery, [561f](#), [562](#)
- Medial collateral ligament (MCL), [802](#), [802f](#)
 - examination of, [808b](#)
 - tear, [805](#)
- Medial epicondyle, [801](#), [801f](#)
- Medial epicondylitis, [772](#), [832t](#)
- Medial femoral condyle, [805](#), [805f](#)
- Medial joint compartment, knee, [805](#), [805f](#)
- Medial malleolus, [811](#), [811f](#), [813](#)
- Medial meniscus, [801f](#), [802](#), [802f](#), [805](#), [807b](#)
 - tear, [805](#), [807](#)
- Medial tibial plateau, [805](#), [805f](#)
- Median nerve, [771](#), [775](#), [775f](#)

- Mediastinal crunch, [484t](#)
- Mediastinum, [489](#)
- Media, venous, [564](#)
- Medical ethics, [25–30](#)
- Medications
 - and fever, [212](#)
 - and weight change, [213](#)
- Medullated nerve fibers, optic disc, [390t](#)
- Megaloencephaly, [954](#)
- Meibomian glands, [356](#), [357f](#)
- Melanin, [283](#)
- Melanoma, [301](#)
 - acral, [318t](#)
 - amelanotic, [316t](#)
 - with blue-black areas, [319t](#)
 - malignant, [306t](#)
 - Melanoma Risk Assessment Tool, [301–302](#)
 - and mimics, [316t–319t](#)
 - risk factors for, [301](#), [301b](#)
 - screening for, [303–305](#)
 - ABCDE rule, [303b–304b](#)
 - in situ, [317t](#)
- Melanonychia, [325t](#)
- Melena, [618](#), [627](#), [663t](#), [731](#)
- Memory
 - in mental status examination, [260](#)
 - recent, [260](#)
 - remote, [260](#)
- Menarche, [702b](#)
- Ménière disease, [401](#)
- Meningitis, [1079t](#)
- Meningomyeloceles, [984](#)
- Meniscus, [801f](#), [802](#), [802f](#)
 - lateral, [801f](#), [802](#), [805](#), [807b](#)
 - medial, [801f](#), [802](#), [802f](#), [805](#), [807](#), [807b](#)
- Menopause, [702b](#), [704](#), [718](#)
 - early, [704](#)

- Menorrhagia, [703](#)
- Menstrual cycles, [702](#)
- Mental disorder, [244](#)
 - central nervous system structures and, [268t–269t](#)
 - health history, [244–251](#)
 - anxiety, excessive worrying, [246–247](#), [246b](#)
 - common or concerning symptoms, [245](#)
 - depressed mood, [247–249](#)
 - medically unexplained symptoms, [251](#)
 - memory problems, [249–250](#)
 - health promotion and counseling, [236–237](#)
 - blood pressure and dietary sodium, [237](#)
 - depression, screening for, [236](#)
 - neurocognitive disorders, screening for, [264–266](#)
 - substance use disorders, screening for, [267](#)
 - suicide risk, assessment for, [263–264](#)
 - mental status examination, [252](#)
 - appearance and behavior, [252–253](#)
 - cognitive function, [259–260](#)
 - mood, [255](#)
 - perceptions, [258](#)
 - speech and language, [253–254](#), [254b](#)
 - thoughts, [255–256](#)
 - neurocircuitry of, [270t](#)
 - physical examination, [251](#)
 - prevalence of, [244](#), [245b](#)
 - recording findings, [262](#)
- Mental status, of newborns, [987](#)
- Mesenteric ischemia, [656t–657t](#)
- Metabolic syndrome, [538](#)
- Metacarpals, [774](#), [774f](#)
- Metacarpophalangeal joint (MCP), [774](#), [774f](#), [778](#), [778f](#)
- Metatarsalgia, [814](#)
- Metatarsal heads, [811](#), [814](#), [814f](#)
- Metatarsophalangeal joint, [811](#), [811f](#), [813](#), [813f](#)
 - testing integrity of, [816](#)
- Metatarsus adductus, [986](#)

- Methicillin-resistant Staphylococcus aureus (MRSA), [121](#)
- Metrorrhagia, [703](#)
- Microaneurysms, diabetic retinopathy, [393t](#)
- Microcephaly, [953](#), [962](#)
- Micrognathia, [963](#)
- Micropenis, [981](#)
- Microscopic hematuria, [631](#)
- Micturition syncope, [542t–543t](#)
- Midclavicular line, [444](#), [444f](#)
- Middle turbinate, [399](#), [399f](#)
- Midsternal line, [444](#), [444f](#)
- Midsystolic murmurs, [552t–553t](#)
- Migraine, [912t–913t](#)
- Migraine headache, [853](#), [912t–913t](#)
- Mild cognitive impairment (MCI), [265b](#)
- Milia, [960b](#)
- Miliaria rubra, [959b](#)
- Milk letdown, [594](#)
- Milk lines, [593](#), [593f](#)
- Mill test, [773](#)
- Mindfulness, [17](#)
- Mini-Mental State Examination, for dementia, [264](#)
- 10-minute geriatric screener, [1141–1142](#), [1142b–1143](#)
- Miosis, [360](#), [370](#)
- Mitral stenosis, [477t](#)
- Mitral valve, [491](#), [492f](#)
 - opening of, [495](#), [495f](#)
- Mittelschmerz, [705](#)
- Modified Checklist for Autism in Toddlers (MCHAT), [938](#)
- Molluscum contagiosum, [1064t](#)
- Monilethrix, [324t](#)
- Monoarticular arthritis, [749](#)
- Monocular diplopia, [863](#)
- Mons pubis, [697](#), [697f](#)
- Montgomery glands, [593](#), [593f](#)
- Mood, in mental status examination, [255](#)
- Morbilliform drug eruption, [306t](#)

- Morning stiffness, 751
- Morton neuroma, 814
- Motility disorders, 660t
- Motivational interviewing, 58, 58b, 168, 168b
- Motor behavior, in mental status examination, 252
- Mouth, 419–420, 419f, 420f. *See also* Throat and oral cavity
 - inspection of, 425
- Movements, involuntary, 922t–923t
 - athetosis, 923t
 - choreiform movements, 923t
 - dystonia, 923t
 - oral–facial dyskinesias, 922t
 - tics, 923t
- Mucoid sputum, 451
- Mucopurulent cervicitis, 710, 723t
- Mucosal rings and webs, 658t
- Mucous membrane, nasal cavity, 399
- Mucous patch of syphilis, 439t
- Müller’s muscle, 356, 357f
- Multinodular goiter, 353t
- Murmur(s), 496–497, 515, 520
 - of aortic stenosis, 527
 - changes with age, 501
 - chest wall location and origin of, 497, 497b
 - continuous, 526b, 556t
 - crescendo, 526b
 - crescendo-decrescendo, 526b
 - decrescendo, 526b
 - diastolic, 523, 525, 525b, 527b
 - of hypertrophic obstructive cardiomyopathy, 528
 - identification of, 497, 523, 523b, 524f
 - bedside maneuvers for, 528–529, 528b
 - intensity and grade, 526, 527b
 - location of maximal intensity, 527
 - pansystolic (holosystolic), 554t
 - pitch of, 527
 - plateau, 526b

- during pregnancy, [525](#), [1097](#)
- pulmonary flow, [1023](#), [1049](#)
- quality of, [527](#)
- radiation of, [520](#), [521f](#)
- regurgitant, [496](#)
- shape of, [526](#), [526b](#)
- systolic, [523](#), [525](#), [525b](#), [527b](#)
- timing of, [523](#)
- Murphy sign, [648](#)
- Muscles of mastication, [757f](#), [758](#)
- Muscle spasm, [789](#)
- Muscle strength, [870](#)
 - testing, [870–877](#), [870b](#)
- Muscle stretch reflexes, [885–891](#)
- Muscle stretch response, [850](#), [850b](#)
- Muscle tone, [869–870](#)
 - disorders of, [928t](#)
- Musculoskeletal disorders, systemic manifestations, [826t](#)
- Musculoskeletal stiffness, [751](#)
- Musculoskeletal system, [745](#)
 - anatomy and physiology
 - articular and extraarticular joint structures, [748](#)
 - bursae, [748](#)
 - joints, [745–748](#)
 - health history
 - joint pain, [749–752](#)
 - low back pain, [752–753](#)
 - neck pain, [752](#)
 - health promotion and counseling, [818](#)
 - fall prevention, [823](#)
 - low back pain, [818](#)
 - osteoporosis, [819–823](#)
 - physical examination, [754–756](#)
 - inspection, [755](#)
 - muscle strength, [756](#)
 - palpation, [755](#)
 - range of motion, [756](#)

- special maneuvers, 756
- recording findings, 817
- regional joint examinations, 756
 - ankle and foot joints, 811–816
 - elbow joint, 771–773
 - hip joint, 791–800
 - knee joint, 800–809
 - knee joint effusions, tests for, 809–810
 - shoulder joint, 759–770
 - temporomandibular joint, 757–759
 - vertebral spine, 783–791
 - wrist and hand, 773–783
- special techniques
 - leg length, measuring, 816, 816f
 - limited motion of joint, describing, 816–817, 816f
- Myalgias, 749
- Myasthenia gravis, 856
- Mydriasis, 370
- Mydriatic drops, 373
 - contraindications for, 373
- Myelin sheaths, 842
- Myocardial contractility, 498
- Myocardial infarction, 478t–479t, 542t–543t
- Myomas of uterus, 725t
- Myopia, 362, 365, 365f, 375, 1010
- Myxedema, facies in, 352t

N

- Nabothian cysts, 722t
- Nail plate, 283, 283f
- Nails, 282
 - anatomy and physiology, 283–284, 283f
 - findings in or near, 325t–326t
 - health history, 284–285
- Narrow-angle glaucoma, 370
- Nasal cavity, 399, 399f, 400f

- inspection of, 409, 409f, 410
- malignant tumors of, 410
- Nasal congestion, 402–403
- Nasal flaring, in newborn/infant, 970
- Nasal mucosa, 410
- Nasal polyp, 410, 410f
- Nasal septum, 399, 399f
 - inspection of, 410, 410f
- Nasal tip, tenderness of, 409
- NASCENT study, 511
- Nasolacrimal duct, 357, 357f, 399
 - obstruction, 378, 378f
- Nasopharynx, 399
- Natal teeth, 968
- National Academy of Medicine, recommendations for calcium and vitamin D intake, 821, 822b
- National Center for Health Statistics, 953
- National Health and Nutrition Examination Survey (NHANES), 236
- National Heart, Lung, and Blood Institute, 174b
- National Institute on Drug Abuse (NIDA), 171
- National Institutes of Health (NIH), 218, 220, 266
- National Lung Screening Trial (NLST), 207, 468
- National Osteoporosis Foundation, 820
- Natural frequencies, 203, 203b
- Nausea and vomiting, 624
- NAVEL mnemonic, 796
- Near reaction, 359, 359f
- Near-syncope, 857
- Neck
 - anatomy and physiology, 337–341
 - anterior and posterior triangle, 337, 338f
 - great vessels, 338, 338f
 - lymph nodes, 340–341, 340f
 - midline structures, 339, 339f
 - surface anatomy, anterior view, 339, 339f
 - examination techniques
 - carotid arteries and jugular veins, 348

- cervical lymph nodes, 343–345, 344f
- thyroid gland, 346–347, 346f, 347f
- trachea, 345, 345f
- health history, 341–342
 - neck mass or lump, 342
 - thyroid mass/nodule/goiter, 342
- health promotion and counseling, 349–350
 - thyroid cancer, screening for, 349–350
 - thyroid dysfunction, screening for, 349
- mass, 342, 345
- pain, 752
- physical examination, 127, 342
- recording findings, 348
- stiffness, 786
- Neer impingement sign, 769b
- Negative predictive value (NPV), 1973
- *Neisseria gonorrhoeae*, 710, 743t
- Neonatal acne, 1063t
- Neovascularization, diabetic retinopathy, 393t
- Nephrolithiasis, 623
- Nephrotic syndrome, facies in, 352t
- Nervous system
 - anatomy and physiology of, 841–858
 - central nervous system, 841–844
 - motor pathways, 847–848, 847f
 - peripheral nervous system, 844–847
 - sensory pathways, 849–850
 - spinal reflexes, 850, 850b
 - body postures abnormal, 927t–929t
 - disorders of muscle tone, 928t
 - disorders of speech, 901t
 - disorders of the central and peripheral, 907t–909t
 - examination techniques for, 860
 - artery stenosis, screening for, 905–906
 - asterixis (flapping tremor), 895, 895f
 - cerebrovascular disease, 903–905
 - comatose patient, 895–900, 931t

- cranial nerve, 862–867
- diabetic peripheral neuropathy, screening for, 906
- meningeal signs, 892–894
- motor examination, 900–902
- motor pathways, 847–848, 848b, 848f
- motor system, 867–880
- muscle stretch reflexes, 885–892
- sensory system, 880–885
- facial paralysis, types of, 926t
- gait and posture abnormalities of, 911t
- glasgow coma scale, 929t
- health history in, 851
 - abnormal, 856–857
 - absent sensation, 856–857
 - dizziness, 855
 - headache, 852–854, 854b
 - involuntary movements, 858
 - lightheadedness, 855
 - numbness, 856–857
 - seizures, 857
 - tremor, 858
 - weakness, 855–856
- hemiparesis, 870
- meningeal signs, 892–894
- metabolic and structural coma, 930t
- muscle tone, 869
- nystagmus, 924t–925t
- physical examination in, 128, 859–860
 - cranial nerves, 129
 - mental status, 128–129
 - motor system, 129
 - reflexes, 129
 - sensory system, 1129
- primary headaches, 912t–913t
- rigidity, 869
- secondary headaches and cranial neuralgias, 914t–916t
- seizure disorders, 920t–921t

- spasticity, [869](#)
- straight-leg raise, [894](#), [894f](#)
- stroke, types of, [918t](#)–[919t](#)
- tremors and involuntary movements, [922t](#)–[923t](#)
- Neurocognitive disorders. *See also* Mental disorder
 - delirium and dementia, [271t](#)
 - screening for, [264](#)–[266](#)
- Neurofibromatosis, in infants, [1063t](#)
- Neuropathic pain, [233b](#)
- Neuropathic ulcer, [589t](#)
- Nevus
 - acral, [318t](#)
 - blue, [319t](#)
- Newborn, [8](#), [942](#)
 - with abnormal facies, [963](#), [963b](#)–[964b](#)
 - Apgar score, [948](#), [949b](#)
 - appropriate for gestational age (AGA), [951b](#), [952f](#)
 - assessment of, [948](#)
 - birth injury, [946](#)
 - blood pressure in, [954](#)
 - breasts of, [979](#)
 - dehydration in, [961](#)
 - development surveillance, [943](#)
 - gestational age and birth weight, [948](#), [949b](#)
 - Ballard Scoring System, [950f](#)
 - intrauterine growth curves on, [951f](#)
 - newborn classification on, [951b](#)
 - head examination, [961](#)–[964](#)
 - skull symmetry and head circumference, [962](#)–[963](#), [963f](#)
 - sutures and fontanelles, [961](#)–[962](#), [961f](#)
 - health history, [942](#), [942b](#)–[943b](#)
 - initial visit, [942](#)
 - jaundice, [957](#)–[958](#), [958f](#)
 - large for gestational age (LGA), [951](#), [951b](#), [952f](#)
 - liver size in, [980](#), [981b](#)
 - neurologic deficits, [946](#)
 - physical examination, [945](#)–[946](#), [945f](#), [952](#)

- abilities in newborns, 946, 947b
- tips for, 946b
- skin findings, 956–958, 959b–960b, 1063t
- small for gestational age (SGA), 951, 951b, 952f
- temperature instability in, 956
- tremors at rest in, 952
- with undescended testicle, 982
- Nicotine replacement therapy (NRT), 179
- Night sweats, in health history, 212
- Nipple, 593, 593f, 594
 - discharge, 595, 602, 603f
 - pathologic, 596
 - physiologic, 595
 - inspection, 598–599
 - inverted, 599, 599f
 - palpation, 602, 602f
- Nociceptive (somatic) pain, 233b
- Nocturia, 630, 664t–665t
- Nocturnal back pain, unrelieved by rest, 829t
- Nocturnal diarrhea, 626
- Nodule (skin), 288, 288f
- Nodules, breast, 601–602
- Nonaccidental trauma, in childhood, 1068t
- Nonblanching lesions, 291
- Nongonococcal urethritis, 683
- Nonsteroidal anti-inflammatory drugs, for low back pain, 818
- Noonan syndrome, 963
- Norepinephrine, 242, 242b, 243f
- Nose
 - anatomy and physiology, 399, 399f, 400f
 - examination techniques, 409
 - nasal cavity and mucosa, 409–410, 409f
 - nasal septum, 410, 410f
 - surfaces of nose, 409
 - health history, 400
 - epistaxis, 403
 - rhinorrhea and nasal congestion, 402–403

- physical examination, [126](#), [403](#)
- recording findings, [411](#)
- Nosocomial diarrhea, [626](#)
- Nuchal rigidity, [1019](#)
- Nucleus pulposus, [747](#), [784](#)
- Number needed to harm (NNH), [207b](#)
- Number needed to treat (NNT), [207b](#)
- Numeric Rating Scale (NRS), [234](#), [234f](#)
- Nursemaid's elbow, [1030](#)
- Nursing-bottle caries, [1016](#)
- Nursing home, health history taking in, [108](#)
- Nystagmus, [371](#), [402](#), [864](#), [924t](#)
 - horizontal, [925t](#)
 - left-beating, [924t](#)
 - pendular, [924t](#)
 - rotary, [925t](#)
 - vertical, [925t](#)

O

- Obese patient, physical examination of, [131](#)
- Obesity, [169b](#), [170b](#), [213](#), [220b](#)
 - in children, [1005](#)
- Obsessions, [257b](#)
- Obsessive–compulsive disorder (OCD), [247](#), [253](#)
- Obstipation, [624](#), [627](#)
- Obstructive breathing, [480t](#)
- Obstructive sleep apnea (OSA), [453](#), [469](#), [1018](#)
 - epidemiology, [469](#)
 - Epworth sleepiness scale, [470b](#)
 - screening, [470](#)
 - STOP-Bang Questionnaire, [470](#), [471b](#)
- Obtundation, [253b](#)
- Obturator sign, [648](#)
- OCD. *See* Obsessive-compulsive disorder (OCD)
- Oculomotor nerve (CN III), [356](#), [359](#), [359f](#), [361](#)
 - paralysis, [388t](#)

- Odynophagia, [625](#)
- Older adult, [1123](#)
 - advance care directives, [1140](#)
 - anatomic and physiologic changes, [1163t](#)–[1166t](#)
 - anatomy and physiology, [1184](#)–[292](#)
 - abdomen, [1129](#)
 - breasts and axillae, [1129](#)
 - cardiovascular system, [1127](#)–[1128](#)
 - ears, [1127](#)
 - eyes, [1126](#), [1126f](#)
 - female genitourinary system, [1129](#)–[1130](#)
 - male genitourinary system, [1129](#)–[1130](#)
 - musculoskeletal system, [1130](#)
 - nervous system, [1131](#)–[1132](#)
 - nose, mouth, teeth, and lymph nodes, [1127](#)
 - peripheral vascular system, [1128](#)
 - skin, nails, and hair, [1125](#)–[1126](#), [1125f](#)
 - thorax and lungs, [1127](#)
 - vital signs, [284](#)–[285](#)
- an S₃ gallop in, [495](#)
- cancer screening recommendations, [1158](#)–[1159](#), [1158b](#)–[1159b](#)
- elder mistreatment and abuse, [1162](#)
- exercise and physical activity, [1156](#), [1156b](#)
- frailty, [1139](#)–[1140](#)
- health history in, [1132](#)–[1139](#)
 - alcohol, [1138](#)–[1139](#), [1139b](#)
 - communication with, [1132](#)–[1133](#), [1133b](#), [1133f](#)
 - content and pace of visit, [1133](#)–[1134](#)
 - eliciting symptoms and, [1134](#)–[1135](#)
 - geriatric diversity, [1135](#)–[1137](#), [1135b](#)–[1136b](#)
 - nutrition, [1139](#)
 - smoking, [1138](#)
- household safety and fall prevention tips, [1156](#)–[1157](#), [1157b](#)
- and hypothermia, [230](#)
- immunizations, [1157](#), [1157b](#)
- interviewing for appropriate care, [1167t](#)
- palliative care, [1140](#)–[1141](#), [1141f](#)

- physical examination in
 - abdomen, 1149
 - breasts and axillae, 1148
 - cardiovascular system, 1148
 - ears, 1147
 - eyes, 1145–1146
 - female genitalia and pelvic examination, 1149–1150
 - functional status, 1141–1142
 - general survey, 1143
 - male genitalia and prostate, 1150–1151
 - 10-Minute Geriatric Screener, 1141–1142, 1142b–1143b
 - mouth and teeth, 1147
 - musculoskeletal system, 1151, 1151b
 - neck, 1147
 - nervous system, 1151–1152
 - peripheral vascular system, 1149
 - skin, hair, and nails, 1144–1145
 - thorax and lungs, 1147
 - vital signs, 1143–1144
- screening decisions, 1154–1155, 1155f
- visual and hearing impairments, 1155
- Olecranon bursitis, 772, 832t
- Oligoarticular (pauciarticular) arthritis, 749
- Oliguria, 630
- Omphalitis, 980
- Onycholysis, 325t
- Onychomycosis, 326t
- Oocyte, 699
- Open-angle glaucoma, 370
 - chronic, 375
 - primary, 381
- Open-ended questions, 12
- Ophthalmoscope, use of, 373, 374b
- Opioids, for low back pain, 818
- Opposition, thumb, 781, 781f
- Optic atrophy, 391t
- Optic disc, 358, 358f, 375

- abnormalities of, 391t
- examination of, steps for, 375, 375t–376t
- inspection, 375, 375b–377b
- variations of, 390t
- Optic fundus. *See* Fundus
- Optic nerve, 359, 359f
- Optic neuritis, 362
- Optic radiation, 359
- Optic tract, 359, 359f
- Oral candidiasis, 422
 - in infants, 968, 1069t
- Oral–facial dyskinesias, 922t
- Oral hairy leukoplakia, 438t
- Oral mucosa, inspection of, 424, 424f
- Oral presentations, 154–155, 155f
 - of new patient, guideline for, 155b–156b
- Oral temperature, 230–231, 230f
- Orbit, 355
- Orbital tumor, 372
- Orchitis, 681, 684, 1025
 - acute, 693t
- Orgasm, 700
- Orientation, in mental status examination, 259
- Oropharyngeal dysphagia, 625, 658t
- Orthopnea, 501, 504
- Orthostatic hypotension, 226–227, 542t–543t, 1144
- Ortolani test, 984, 984f
- OSA. *See* Obstructive sleep apnea (OSA)
- Osler–Weber–Rendu syndrome, 431t
- Osmotic diarrhea, 661t
- Osmotic purgatives, abuse of, 661t
- Ossicles, 397, 397f
- Osteoarthritis (OA), 824t–825t
 - hands, 833t
 - knee, 805, 807
- Osteomas, 398, 405, 405f
- Osteopenia, 819

- Osteoporosis, 819–823
 - fracture risk assessment, 820–821
 - and fractures, 819
 - measuring bone density, 820
 - prevalence, 819
 - risk factors, 819b
 - screening recommendations, 820
 - treatment of, 821–823
- Otitic barotrauma, 416t
- Otitis externa, 398, 401, 1011
 - acute, 401, 404, 405, 405f
 - chronic, 405
- Otitis media, 398, 401, 404
 - in children, 1012–1013, 1069t
 - with effusion, 416t, 1013
 - purulent, 406, 416t
- Otolith organs, 398, 399
- Otoscopic examination, in children, 1011–1012, 1011b, 1012f
- Ottawa ankle and foot rules, 813
- Ottawa Charter for Health Promotion, 160
- Ovarian cancer, 718, 726t
- Ovarian cysts, 726t
- Ovarian torsion, 704
- Ovaries, 615, 699, 700f
 - function of, 699
 - palpation of, 713–714, 713f
- Overflow incontinence, 667t
- Overweight, 213, 220b
- Oxyhemoglobin, 283

P

- PAD. *See* Peripheral arterial disease (PAD)
- Paget disease
 - of bone, 343
 - of breast, 599–600
- Pain

- abdominal, 618–625, 654t–657t (*See also* Abdominal pain)
- acute, 233
- in and around joints, 824t–825t
- assessment of, 234–235
 - patient's history, 234
 - severity of pain, 234–235, 234f
- breast, 595
- chronic, 233
- on defecation, 731
- defined, 232
- in ear, 401
- health disparities in, 235
- in health history, 214
- joint, 749–752
- in legs or arms, 568–569
- neck, 752, 827t
- in shoulders, 830t–831t
- types of, 233, 233b
- Painful arc test, 767, 768b
- Painless jaundice, 629
- Pain provocation test, shoulder joint, 767, 768b–769b
- Palliative care, in older adult, 1139–1140
- Pallor, 283, 454, 580, 580f
- Palpation, 122, 124b
 - abdomen, 637–638
 - ankle and foot joints, 813–814, 813f, 814f
 - arm, 571–573
 - axilla, 603–604
 - breasts, 600–603, 600f–603f
 - chest wall, 516–520
 - elbow joint, 772, 772f
 - epitrochlear nodes, 573, 573f
 - hip joint, 795–797
 - knee joint, 804–806, 805f, 806f
 - legs, 575–578, 577b
 - liver, 640–641, 641f
 - musculoskeletal system, 755

- nipple, 602, 602f
- ovaries, 713–714, 713f
- penis, 683
- radial pulse, 229, 229f, 572, 572f
- scrotum, 684, 684f
- shoulder joint, 763–765
- spleen, 643, 643f, 644f
- thyroid gland, 346–347, 347f
- trachea, 345, 345f
- vertebral spine, 788
- wrist and hand joints, 777–778, 777f, 778f
- Palpebral conjunctiva, 356, 357f
- Palpebral fissure, 356
- Palpitations, 503–504
- Pancreatic cancer, 656t–657t
- Pancreatitis
 - acute, 654t–655t
 - chronic, 656t–657t
- Panic disorder, 247, 478t–479t
- Pannus, 669t
- PanOptic direct ophthalmoscope, 373
- Pansystolic (holosystolic) murmurs, 554t
- Papillae, tongue, 420, 420f
- Papilledema, 376b, 376f, 391t
- Pap smears, 699, 699f, 711, 711b–712b
- Papule, 287, 287f, 307t–308t
- Paradoxical breathing, 971
- Paradoxical irritability, 1019
- Paradoxical pulse, 513, 546t
- Paranasal sinuses
 - anatomy and physiology, 399, 399f, 400f
 - examination techniques, 409, 410, 410f
- Paraphasias, 254
- Paraphimosis, 683
- Paraspinal muscles, 785
- Parasternals, 448
- Parasympathetic nervous system, 845

- Parathyroid hormone (PTH), [821](#)
- Paraurethral (Skene) glands, [698](#)
- Parents' Evaluation of Developmental Status (PEDS), [938](#)
- Paresthesia, [856](#)
- Parietal pain, [619](#)
- Parietal pleura, [448](#)
 - irritation of, [448](#)
- Parkinson disease, facies in, [352t](#)
- Parkinsonian gait, [911t](#)
- Paronychia, [325t](#)
- Parotid duct, [335](#), [337f](#)
- Parotid gland, [335](#), [337f](#)
- Parotid gland enlargement, facies in, [352t](#)
- Paroxysmal nocturnal dyspnea (PND), [504](#)
- Paroxysmal supraventricular tachycardia (PSVT), [504](#), [954](#)
 - in children, [1062t](#)
- Pars tensa, [397](#), [397f](#)
- Partial lobar obstruction, [485t](#)
- Partner Violence Screen (PVS), [172](#)
- Passive range of motion, [748](#), [756](#)
- Past medical history, [80b](#), [88–90](#)
 - adult illnesses, [88–89](#)
 - allergies, [90](#)
 - childhood illnesses, [88](#)
 - documentation, [89–90](#)
 - gathering information, [88–89](#)
 - health maintenance, [89](#)
 - medications, [90](#), [90f](#)
 - mental health, [88](#), [88b](#)
- Patch, [287](#), [287f](#)
- Patella, [800](#), [801](#), [806](#)
 - swelling over, [804](#)
- Patellar tendon, [801](#), [804](#)
 - tear of, [806](#)
- Patellar tracking, [801](#), [802](#)
- Patellofemoral grinding test, [806](#)
- Patellofemoral joint, [801](#)

- compartment, 806
- Patellofemoral pain syndrome, 806
- Patent ductus arteriosus (PDA), 556t, 974, 1075t
- Patient
 - angry/aggressive, 63, 63f
 - anxious, 217
 - bedbound, 130
 - comatose, 895–900
 - dying, 68, 68f
 - flirtatious, 64
 - nonadherent, 67
 - obese, 131
 - silent, 61
 - talkative, 61–62
 - wheelchair bound, 130
- Patient–clinician relationship, building of, 5
 - clinical record, review of, 5–6
 - environment in, 5, 5f
 - establishing rapport with specific populations
 - adolescents, 8–9
 - LGBTQ patients, 11, 11b, 11f
 - newborns and infants, 8
 - older adults, 9, 9f
 - patients with disabilities, 9, 9b–10b
 - young and school-aged children, 8, 8f
 - gender pronouns, obtaining of, 7–8, 7b
 - goals for interview, 6
 - greeting patient and establishing rapport, 6, 6f
 - preferred name, obtaining of, 6–7, 7b
 - setting stage, 5
- Patient Health Questionnaire, 274t–275t, 1161
- Patient positioning, for physical examination, 118–120, 116b–117b
 - dorsal recumbent, 120b
 - high Fowler’s, 120b
 - lateral recumbent, 120b
 - lithotomy, 119b
 - prone, 119b

- reverse trendelenburg, 120b
- semi-Fowler's, 120b
- sitting, 119b
- standard Fowler's, 120b
- standing, 119b
- supine, 119b
- trendelenburg, 119b
- Patient Problem List, 5, 152–154, 153b
- Patrick test, 800, 800f
- PDA. *See* Patent ductus arteriosus (PDA)
- Peaceful tachypnea, 974
- Peau d'orange, breast, 598
- Pectoralis major, 592, 592f
- Pectoriloquy, 463
- Pedicle, vertebra, 783, 784f
- *Pediculosis pubis*, 708
- Pelvic cavity, 616–617, 617f
- Pelvic diaphragm, 700f, 701
- Pelvic examinations, 705–706, 706b
- Pelvic floor
 - anatomy of, 700–701, 700f
 - disorders, 714
 - muscles, 700, 714
 - weakness of, 700
- Pelvic inflammatory disease (PID), 703, 726t
- Pelvic pain, 704
 - acute, 704
 - chronic, 705
- Pelvis, 700–701, 700f
- Pemberton sign, 347
- Penis, 677, 677f
 - abnormalities of, 692t
 - carcinoma of, 692t
 - inspection, 682–683, 683f
 - palpation, 683
 - shaft of, 677
- Peptic ulcer, 654t–655t

- Perceptions, 258
 - abnormalities of, 258b
 - in mental status examination, 258
- Percussion, 122, 124b
 - chest, 457–460, 458b, 465
 - infant's abdomen, 980
 - kidneys, 644, 644f
 - liver, 639, 639f
 - notes, 458–459, 458b
 - sbdomen, 636–637
 - spleen, 641–642, 642f
 - urinary bladder, 645
- Perennial allergic rhinitis, 1068t
- Perforating vein, 565, 565f
- Performance bias, 206b
- Pericardial effusion. *See* Effusion, pericardial
- Pericarditis, 478t–479t
- Perilymph, 398
- Perimenopause, 704
- Perineal membrane, 700f, 701
- Periodic breathing, 955, 970
- Periodontal disease, 428
- Peripheral arterial disease (PAD), 568, 584t–585t
 - abdominal, flank, or back pain, 569–570
 - assessment for, 578–580
 - cold, numbness, pallor or discoloration in legs/hair loss, 569
 - epidemiology of, 582
 - history in, 568–570
 - lower extremity, 582
 - pain or swelling in legs or arms, 568–569
 - screening for, 582
 - warning signs, 569b
- Peripheral edema, 501, 583t
- Peripheral nervous system (PNS), 841
 - cranial nerves, 845, 846b
 - disorders of, 908t–909t
 - peripheral nerves, 845

- Peripheral pulses, in infants, 979, 979b
- Peripheral vascular system, 561
 - anatomy and physiology
 - arterial system, 561–564
 - lymphatic system, 565–566
 - transcapillary fluid exchange, 567, 567f
 - venous system, 564–565
 - examination techniques, 571
 - abdomen, 573
 - ankle–brachial index, 578–580
 - arms, 571–573
 - arterial perfusion of hand, 580–581
 - legs, 574–578
 - health history, 567–568
 - peripheral arterial disease, 568–570
 - peripheral venous disease, 570
 - health promotion and counseling, 581
 - abdominal aortic aneurysm, 582
 - lower extremity peripheral artery disease, 582
 - physical examination, 570
 - recording findings, 581
- Peripheral venous disease, 570
- Perirectal/perianal abscess, 734
- Peritonitis, 619, 623, 637, 670t, 980
 - assessment of, 638
 - causes of, 638
 - signs of, 638, 638b
- Peritonsillar abscess, 1018
- Persistent depressive disorder (PDD), 249
- Personal and social history, 80b, 90–91
 - activities of daily living, 90, 91b
 - alcohol history, 94
 - AUDIT-C test, 94
 - CAGE Questionnaire, 94
 - clues to abuse, 93b
 - familial and social relationships, 92–93, 93b
 - illicit drug use history, 94

- sexual history, [94–95](#)
 - five Ps+, [96b–97b](#)
- sexual orientation and gender identity (SOGI), [91–92](#), [91b–92b](#)
- spiritual history, [97–98](#)
 - FICA Spiritual Tool, [98b](#)
- summary of social history, [98](#), [99b–100b](#)
- tobacco use history, [94](#)
- Personal hygiene, in mental status examination, [253](#)
- Personal protective equipment (PPE), use of, [122](#), [122f](#), [122b](#)
- Pertinent negatives, [86](#)
- Pertinent positives, [86](#)
- Pertussis, [186](#), [1079t](#)
- Petechiae, [290](#), [321t](#)
 - in buccal mucosa, [435t](#)
- Peutz–Jeghers syndrome, [431t](#)
- Peyronie disease, [692t](#)
- Phalanges, [774](#), [774f](#)
- Phalen sign, [783](#), [783f](#)
- Pharyngitis, [422](#), [432t–433t](#)
- Pharynx, [421](#), [421f](#), [426–427](#), [426f](#). *See also* Throat and oral cavity
- Phimosis, [683](#)
- Phobias, [257b](#)
- Physical activity
 - counseling guidelines for, [175–176](#)
 - 2018 Physical Activity Guidelines for Americans, [175b](#)
- Physical examination, [4](#), [15](#), [15f](#), [113–114](#), [113f](#), [214](#)
 - of adolescents, [1046](#), [1046f](#)
 - of children, [1001–1003](#)
 - comprehensive vs. focused, [114](#)
 - documentation of findings, [132](#), [132b–133b](#)
 - general observation, [214](#) (*See also* General survey)
 - head to toe
 - abdomen, [128](#)
 - anterior thorax and lungs, [127](#)
 - back, [127](#)
 - breasts and axillae, [127](#)
 - cardiovascular system, [127–128](#)

- general survey, 126
- head, eyes, ears, nose, throat, 126–127
- lower extremities, 128
- neck, 127
- nervous system, 128–129
- posterior thorax and lungs, 127
- rectal and genital examinations, 129
- skin, 126
- vital signs, 126
- of infants, 947–948, 947f, 948f
- of newborn, 945–946, 945f, 952
- of older adults, 1141
- in pregnancy, 1093–1102
- recording findings of, 235–236
- specific patient situations and, 129–132
 - bedbound, 130
 - obese patient, 131
 - patient in pain, 131
 - patient on special precautions, 131–132
 - postprocedure, 130–131
 - wheelchair bound, 130
- steps in preparing for, 115b
 - approach to patient, 115
 - cardinal techniques of examination, 122, 124b
 - clear instructions, 121
 - draping the patient, 118–120, 120b–121b
 - equipment and supplies, 116, 116b–118b
 - keeping patient informed, 121
 - lighting and environment, 115–116
 - making patient comfortable, 118–121
 - patient positioning, 118–121, 119b–120b
 - patient privacy and comfort, 118
 - sequence of examination, 124–126, 125b
 - standard and universal precautions, 121–122, 122b, 123b
- Physiologic cup, 390t
- Physiologic nodularity, female breast, 594
- Pigeon chest, 481t

- Pilar cysts, [311t](#), [312t](#), [343](#)
- Pilonidal cyst and sinus, [741t](#)
- Pilosebaceous glands, [283](#), [284](#)
- Pinguecula, [386t](#)
- Piriformis syndrome, [828t](#)
- Pitting edema, [567](#), [578](#), [578f](#), [583t](#)
 - scale, [578](#)
- Pityriasis rosea, [308t](#)
 - in children, [1065t](#)
- Plagiocephaly, positional, [962](#), [962f](#)
- Plantar fascia, [812](#)
- Plantar fasciitis, [813](#)
- Plantar flexion, [811](#)
 - testing, [877](#), [877f](#)
- Plantar warts, [837t](#), [1064t](#)
- Plaque, [288](#), [288f](#)
- Plaque psoriasis, [308t](#)
- Plateau murmur, [526b](#)
- Pleurae, [448](#)
- Pleural effusion, [448](#), [459](#), [459f](#), [486t](#)
 - exudates, [448](#)
 - transudates, [448](#)
- Pleural friction rubs, [463](#), [484t](#)
- Pleural space, [448](#)
- Pleurisy, acute, [671t](#)
- Pleuritic pain, [478t](#)–[479t](#)
- Pleximeter finger, [457](#), [457f](#)
- Plexor finger, [457](#), [457f](#)
- PMS. *See* Premenstrual syndrome (PMS)
- Pneumatic otoscopy, [1012](#)–[1013](#), [1013f](#)
- Pneumococcal vaccine, [184](#)–[185](#), [185b](#)
 - PCV13, [184](#)–[185](#), [185b](#)
 - PPSV23, [185](#), [185b](#)
- Pneumonia, [472t](#)–[473t](#)
 - aspiration, [447](#)
 - bacterial, [476t](#)
 - in infants, [970](#), [971](#)

- in young children, 1020
- Pneumothorax, 486t
- Poikiloderma, 330t
- Poikilothermia, 577
- Point of maximal impulse (PMI), 490, 517
 - diffuse PMI, 518
 - hyperkinetic, 519
- Polio, 1078t
- Polyarthrititis, 749
- Polymyalgia rheumatica, 824t–825t
- Polyps
 - endometrial, 703
 - nasal, 410, 410f
 - of rectum, 742t
- Polyuria, 630, 665t
- Popliteal aneurysm, 576
- Popliteal artery, 564, 564f
- Popliteal cyst, 806
- Popliteal fossa, 576, 576f
- Popliteal pulse, 576, 576f
- Portal vein, 564
- Positive predictive value (PPV), 197
- Postcoital bleeding, 703
- Postconcussion headache, 916t–917t
- Posterior chamber, eye, 357, 357f
- Posterior cruciate ligament (PCL), 803, 809b
- Posterior drawer sign, 809b
- Posterior superior iliac spine, 792, 792f
- Posterior talofibular ligament, 811f, 812
- Posterior tibial (PT) artery, 564, 564f
- Posterior tibial pulse, 577, 577f
- Posterior triangle, pelvis, 701
- Postictal state, 217
- Postmenopausal bleeding, 702b, 704
- Postnasal drip, 476t
- Postprocedure patient, physical examination of, 130–131
- Post-test disease probability, 199

- Postural hypotension, [1144](#)
- Posture
 - abnormal, [927t](#)
 - decerebrate rigidity, [927t](#)
 - decorticate rigidity, [927t](#)
 - in general survey, [217](#)
 - hemiplegia, [927t](#)
 - in mental status examination, [252](#)
- Pouch of Douglas, [700](#)
- Preauricular cyst, [969](#), [969f](#)
- Precision, [205](#)
- Precocious adrenarche, [1025](#)
- Precocious puberty, [1025](#), [1027](#), [1053](#)
- Predictive values, [197](#)
- Preeclampsia, [1096b](#)
- Pregnancy
 - anatomy and physiology of, [1083–1087](#), [1117t–1119t](#)
 - adnexae, [1087](#)
 - breasts, [1087](#), [1087f](#)
 - cervix, [1086](#)
 - external abdomen, [1084](#)
 - uterus, [1085](#), [1085f](#)
 - vagina, [1085–1086](#)
 - health promotion and counseling, [1105b–1106b](#)
 - aneuploidy screening and testing, [1114](#)
 - exercise and physical activity, [1107–1108](#)
 - immunizations, [1110](#)
 - laboratory screenings, prenatal, [1111–1114](#)
 - nutrition, [1106–1107](#)
 - perinatal depression, screening for, [1110](#)
 - prenatal supplementation, [1114–1115](#)
 - substance abuse, [1108–1109](#)
 - unintended, [1115–1116](#), [1116b](#)
 - weight gain, [1107](#), [1107b](#)
 - initial prenatal history, [1088–1092](#), [1089b–1090b](#)
 - physical examination in, [1093–1102](#)
 - abdomen, [1098–1099](#)

- anus, rectum, and rectovaginal septum, 1101
- breasts, 1097–1098, 1097f
- equipment for examining, 1095, 1095b
- extremities, 1102
- genitalia, 1099–1101
- head and neck, 1096–1097
- heart, 1097
- height, weight, and vital signs, 1095–1096
- positioning, 1094, 1094f
- thorax and lungs, 1097
- preeclampsia in, 1096b
- subsequent prenatal visits, 1092
- Pregnancy tumor, 436t
- Preload, 498
- Premature adrenarche, 1053
- Premature ovarian failure, 704
- Premenstrual dysphoric disorder (PMDD), 247
- Premenstrual syndrome (PMS), 702b, 703
 - criteria for diagnosis, 703
- Prepatellar bursa, 803
- Prepatellar bursitis, 804, 806
- Prepuce, 677, 677f, 683, 697, 697f
- Preretinal hemorrhages, 393t
- Presbycusis, 407, 412
- Presbyopia, 362, 365, 365f
- Presenting problem, 12
- Pressure injuries, 298, 331t
 - deep tissue, 332t
 - risk factors for, 331t
 - stage 1, 331t
 - stage 2, 331t
 - stage 3, 332t
 - stage 4, 332t
 - staging system for, 298, 299b
 - unstageable, 332t
- Pressure overload, 498
- Presyncope, 402, 413t

- Pre-test disease probability, 199
- Pretibial edema, 574, 574f
- Prevalence of disease, 197–198, 198b
- Preventive care, 160
- Primary aging, 1124
- Primary open-angle glaucoma (POAG), 381
- Primary prevention, 161
- Primary syphilis, 691t
- Primitive reflexes, 990
 - abnormalities in, 990
 - assessment of, 990
 - asymmetric tonic neck reflex, 991, 991b
 - Landau reflex, 991, 991b
 - Moro reflex, 991, 991b
 - palmar grasp reflex, 990, 990b
 - parachute reflex, 992, 992b
 - placing and stepping reflex, 992, 992b
 - plantar grasp reflex, 990, 990b
 - positive support reflex, 992, 992b
 - rooting reflex, 990, 990b
 - trunk incurvation reflex, 991, 991b
- Prior menstrual period (PMP), 702
- Problem representation, 139–140, 139b–140b
 - documentation of, 146–147, 147b
- Prochaska model, 539
- Progress note, 152
 - example of, 157t–158t
- Prolapse
 - of rectum, 741t
 - of urethral mucosa, 720t
 - of uterus, 725t
- Pronator drift, 870
 - test for, 870, 870f
- Pronator teres, 771, 771f
- *Propionibacterium acnes*, 329t
- Proptosis, 368, 372, 372f, 377
- Prostate cancer, 737–739, 743t

- epidemiology, 737
- prevention, 737
- screening, 737–738
 - decision aids for, 738, 739b
 - guidelines on, 738, 739b
 - shared decision making, 738
- Prostate gland, 729, 729f. *See also* Anus, rectum, and prostate
 - abnormalities of, 743t
 - apex of, 729
 - base of, 729
 - examination, 735, 735f
 - lobes, 729–730
 - normal, 743t
- Prostate, Lung Colorectal, and Ovarian Cancer Screening Trial (PLCO), 738
- Prostate-specific antigen (PSA) blood test, 737
- Prostatitis, 743t
- Protuberant abdomen, 636, 646, 669t, 1023
- Proximal interphalangeal joint (PIP), 774, 774f
- Proximal limb weakness, 856
- Pruritus, 285, 629
- Pruritus ani, 733
- Pseudogynecomastia, 595
- Pseudoisochromatic color plates, for color vision defects, 367, 367f
- Psoas bursa, 794, 797
- Psoas muscle, 785
- Psoas sign, 648
- Psoriasis, 290, 343
- Pterygium, 387t
- Pterygoid muscles, 757f, 758
- Ptosis, 385t, 864, 864f
- Pubic tubercle, 613, 613f, 678, 679f, 792, 792f, 796
- Pubis, 792
- Pulmonary artery, 489, 489f, 490, 491f, 519
- Pulmonary artery tap, 519
- Pulmonary edema, 501
- Pulmonary embolism (PE), 477t, 570

- acute, 474t–475t
- massive, 544t–545t
- Pulmonary flow murmur, 1023, 1049
- Pulmonary function, clinical assessment of, 466
- Pulmonary tuberculosis, 476t
- Pulmonary valve stenosis, 1073t
- Pulmonic valve, 491, 491f
- Pulse pressure, 499, 499f, 546t
- Pulsus alternans, 512, 546t
- Pulsus paradoxus, 513
- Pulsus parvus, 572
- Pulsus tardus, 572
- Punctate depressions of nail plate, 326t
- Pupils, 355f, 356, 356f
 - abnormalities of, 388t
 - in comatose patients, 931t
 - equal, 388t
 - inspection of, 370–371
 - light reaction, 370–371
 - near reaction, 371
 - pupillary sizes, 370, 370f
 - small, irregular, 388t
- Pustule, 288, 288f, 310t
- Pyelonephritis, 630
- Pyloric stenosis, 981
- Pyogenic granuloma, 436t
- Pyrexia, 230

Q

- Quadriceps atrophy, 804
- Quadriceps femoris, 802, 802f

R

- Radial artery, 563, 563f
- Radial nerve, 771, 771f, 775f

- Radial pulse, palpation of, [229](#), [229f](#), [572](#), [572f](#)
- Radiocarpal joint, [773](#), [774f](#)
- Radiohumeral joint, [771](#), [771f](#)
- Radioulnar joint, [771](#), [771f](#)
- Raloxifene, in breast cancer, [607](#)
- Range of motion (ROM), [756](#)
 - ankle and foot joints, [814](#), [814b](#)
 - cervical spine, [788–789](#), [789b](#)
 - elbow joint, [772](#), [773b](#)
 - fingers and thumb, [780–781](#), [780f](#), [781f](#)
 - hip joint, [797–799](#), [797b–798b](#)
 - knee joint, [807](#), [807b](#)
 - limited, measuring of, [816–817](#)
 - shoulder joint, [765](#), [766b–767b](#)
 - temporomandibular joint, [758–759](#), [759b](#)
 - thoracolumbosacral spine, [789b–790b](#)
 - vertebral spine, [788–791](#)
 - wrist joint, [779](#), [779b](#), [779f](#)
- Rash, [285](#)
- Raynaud disease, [572](#), [572f](#)
- Raynaud phenomenon, [584t–585t](#)
- Rebound tenderness, [638](#), [638b](#), [648](#)
- Recession of gums, [437t](#)
- Rectal cancer, [735](#), [735f](#)
- Rectal shelf, [742t](#)
- Rectal temperature, [230](#), [231](#), [231f](#)
- Rectal thermometers, [956](#), [956f](#)
- Rectocele, [700](#), [701](#), [711](#), [720t](#)
- Rectosigmoid junction, [728](#)
- Rectouterine pouch, [700](#)
- Rectovaginal examination, [714–715](#)
- Rectum, [728](#), [728f](#). *See also* Anus, rectum, and prostate
- Rectus abdominis muscle, [613](#), [613f](#)
- Rectus femoris shortening, [800](#)
- Red eye, [382t–383t](#)
 - acute angle closure glaucoma, [383t](#)
 - acute iritis, [383t](#)

- conjunctivitis, 382t
- corneal injury or infection, 383t
- painful, 363
- painless, 363
- subconjunctival hemorrhage, 382t
- Red reflex, 374b
 - absence of, 374
- 5 α reductase inhibitors (5-ARIs), 737
- Referred pain, 620
- Reflex(es), 128, 129, 850
 - abdominal, 891, 891f
 - Achilles/ankle, 890, 890f
 - acoustic blink, 965–966, 966b
 - anal (anocutaneous), 892
 - biceps, 887, 887f
 - brachioradialis, 888, 888f
 - in comatose patient
 - brainstem, 896, 898–890, 898b
 - corneal, 899–900, 899f
 - gag, 900
 - oculocephalic, 898–899, 898f, 899f
 - oculovestibular, 899
 - pupillary light, 898
 - cremasteric, 1025
 - cutaneous/superficial stimulation, 891–892
 - deep tendon, 988–990, 989f, 1033
 - doll's eye, 965
 - gag, 968, 1016
 - hyperactive, 886
 - hypoactive/absent, 886
 - monosynaptic, 850
 - muscle stretch, 850, 850b, 885–891
 - scale for grading reflexes, 886b
 - older adults and, 1132
 - plantar response, 892, 892f
 - polysynaptic, 850
 - primitive, 990, 990b–992b (*See also* Primitive reflexes)

- quadriceps (patellar), 887f, 889, 889f
- red, 374, 374b, 966
- spinal, 850
- triceps, 888, 888f
- Refractive disorders, 365, 365f
- Refractive error, 375
- Regurgitant murmur, 496
- Regurgitation, 624
- Relative risk, 207b
- Relative risk difference, 207b
- Representation error, 145b
- Reproducibility, 203–205
 - kappa score, 203–204, 204b, 204f
 - precision, 205
- Residents, 107
- Resistance vessels, 562
- Respiratory distress, signs of, 454–455
- Respiratory rate
 - in children, 1008
 - in infants, 955
 - measurement of, 229
- Restless legs syndrome, 858
- Retching, 624
- Retention cysts, 722t
- Retina, 357, 375
 - examination of, steps for, 375, 376t–377t
- Retinal arteries and arteriovenous crossings
 - hypertensive, 392t
 - normal, 392t
- Retinal hemorrhages
 - deep, 393t
 - superficial, 393t
- Retrobulbar hemorrhage, 372
- Retroflexion of uterus, 724t
- Retrosternal goiters, 347
- Retroversion of uterus, 724t
- Reverse isolation, 123b

- Review of systems, 101–103, 101b–102b
- Rheumatic fever, 750
- Rheumatoid arthritis, 824t–825t
 - hand, 833t
- Rheumatoid nodules, 832t
 - ear, 414t
- Rhinitis
 - allergic, 1014
 - purulent, 1014
- Rhinorrhea, 402
- Rhinosinusitis, 402
- Rhonchi, 483t
 - in infants, 973
- Rickets, 985
- Riedel lobe, 673t
- Right lymphatic duct, 565
- Right ventricle (RV), 489–490, 489f
- Rigidity, 638, 638b
- Ringworm, 323t
- Rinne test, 408, 408f
- Romberg test, 880
- Rotator cuff, 759b, 761, 761f, 765
 - disorders, 761
 - tears, 763, 830t
 - tendinitis, 830t
- Rotter's nodes, 595
- Rovsing sign, 648
- Rubella, 1078t

S

- Sacral promontory, 728
- Sacral/sacroiliac pain, 750
- Sacroiliac joint, 792, 792f
 - tenderness, 788, 796
- Sacroiliitis, 796
- Sacrum, 792

- Sagittal suture synostosis, 962
- Salivary glands, 335, 337f
- Salmon patch, 958, 960b
- Salpingitis, 726t
 - acute, 671t
- Salpingo-oophoritis, 726t
- SBP. *See* Systolic blood pressure (SBP)
- Scabies, 311t
 - in children, 1065t
- Scalenes, 448
- Scalp, examination of, 343
- Scanning, 101
- Scaphocephaly, 1066t
- Scaphoid fracture, occult, 777
- Scapula, 760, 760f
- Scapular line, 444, 444f
- Scapular winging, 763, 763f
 - testing for, 763
- Scapulohumeral muscle group, 761, 761f
- Scapulothoracic articulation, 760
- Scarring alopecia, 323t
 - central centrifugal, 323t
 - discoid lupus, 323t
- Schatzki ring, 625
- Sciatica, 753, 828t
- Scissors gait, 911t
- Sclera, 355, 355f, 356f
 - inspection of, 369, 369f
- Scleroderma, 658t
- Scoliosis, 762, 787, 789
 - assessment for, 1055–1056, 1056f
- Scotomas, 363
- Screening
 - basic approach to, 164–166
 - benefits and harms of, 165b
 - biases with studies evaluating, 166b
 - lead-time bias, 166b

- length-time bias, 166b
- selection bias, 166b
- for cervical cancer, 717–718, 717b
- for colorectal cancer, 652–653, 653b
- criteria for, 164b
- for CVD risk factors, 534–538, 535b
- for delirium, 266
- for dementia, 264–265
- for depression, 263
- evidence pyramid, 165f
- guidelines for adults, 169
- for glaucoma, 381
- for hearing loss, 412
- for hepatitis B infection, 651
- for hepatitis C infection, 651
- for hypertension, 236–237
- for IPV and abuse, 171–172, 171b
- for lung cancer, 468
- for melanoma, 303–305
- for obstructive sleep apnea, 469–470
- for peripheral arterial disease, 582
- for prostate cancer, 737–738, 739b
- for sexually transmitted infections, 180–181, 181b
- for skin cancer, 302–303
- for substance use disorders, 170–171, 170b
- for suicide risk, 263–264
- for thyroid cancer, 350
- for thyroid dysfunction, 349
- for tobacco use, 178–180
- for unhealthy alcohol use, 176–177, 177b
- for unhealthy weight and diabetes mellitus, 169–170, 170b
- Screening, Brief Intervention, and Referral to Treatment (SBIRT) program, 178
- Scrotal edema. *See* Edema, scrotal
- Scrotal hernia, 692t
- Scrotal mass, painless, 1025
- Scrotal swellings, 684
- Scrotum, 677f, 678

- abnormalities of, [692t](#)
- inspection, [684](#)
- palpation, [684](#), [684f](#)
- Sebaceous glands, [593](#), [593f](#)
- Sebaceous hyperplasia, [314t](#)
- Seborrhea, [1063t](#)
- Seborrheic dermatitis, [307t](#), [313t](#), [343](#)
- Seborrheic keratosis, [312t](#), [313t](#), [318t](#), [1145](#)
 - inflamed, [317t](#)
- Secondary prevention, [161](#)
- Secondary syphilis, [719t](#)
- Secretory diarrhea, [661t](#)
- Seizures, [857–858](#), [920t](#)
 - focal, [920t](#)
 - generalized, [921t](#)
 - nonepileptic, [921t](#)
- Selection bias, [166b](#), [206b](#)
- Selective estrogen-receptor modulators (SERMs)
 - for breast cancer, [607](#)
 - for osteoporosis, [822](#)
- Self-reflection, [17](#)
- Semantic qualifiers, [147](#), [147b](#)
- Semicircular canals, [397f](#), [398](#), [399](#)
- Semilunar valves, [491](#)
- Semimembranosus bursa, [803](#)
- Seminal fluid, [678](#)
- Seminal vesicles, [677f](#), [678](#), [730](#)
- Seminiferous tubules, [679](#)
- Sense of balance, [398–399](#)
- Sensitivity of test, [196–197](#), [196b](#)
- Sensorineural hearing loss, [398](#), [401](#), [408](#), [417t](#)
- Sensory ataxia, [879](#), [911t](#)
- Serotonin, [242](#), [242b](#)
- Serous effusions, [406](#), [416t](#)
- Serratus anterior, [592](#), [592f](#)
- Seventh-Day Adventists, [24](#)
- Sex-linked congenital red-green deficiencies, [368](#)

- Sexual abuse
 - childhood, 1027
 - physical signs, 1029
- Sexual history, 94–97, 96b–97b
- Sexually transmitted infections (STIs)
 - behavioral counseling for prevention of, 180–183
 - of male genitalia, 691t
 - screening for, 180–181, 181b
 - statistics about, 180b
- Sexual maturity ratings (Tanner stages)
 - in boys, 1051, 1052b
 - in girls
 - breast, 1048b
 - pubic hair, 1054b
- Sexual orientation, 99b
- Shared decision making, 16
- Shingles, 309t
- Shortness of breath, 345, 450, 504
- Short process of malleus, 397, 397f
- Short stature, 217, 1005
- Shotty nodes, 345
- Shoulder heights, unequal, 787
- Shoulder joint, 759
 - acromioclavicular joint, 760, 760f
 - anterior dislocation, 762
 - axiohumeral muscle group, 761–762, 761f, 762f
 - bony structures, 760, 760f
 - dynamic stabilizers, 759, 759b
 - examination, 762
 - inspection, 762–763, 763f
 - palpation, 763–765
 - special maneuvers, 767, 768b–770b
 - glenohumeral joint, 760, 760f
 - range of motion of, 765, 766b–767b
 - scapulohumeral muscle group, 761, 761f
 - static stabilizers, 759, 760b
 - sternoclavicular joint, 760, 760f

- subacromial subdeltoid bursa, 762
- Show-me method, 15
- Sighing respiration, 480t
- Sigmoid colon, 615, 728
- Signature nevus, 319t
- Silent chest, 463
- Silk sign, 982
- Single Alcohol Screening Question (SASQ), 177
- Sinus bradycardia, 1007
- Sinusitis, in children, 1014
- Sinus node, 497
- Sinus tachycardia, 504
- Situs inversus, 637
 - totalis, 517
- Skilled interviewing. *See* Interviewing, skilled
- Skin, 282
 - anatomy and physiology, 282–283, 282f
 - dermis, 282, 282f, 283
 - epidermis, 282, 282f, 283
 - pigments, 283
 - subcutaneous tissues, 282, 282f, 283
 - brown lesions, 316t–319t
 - examination techniques, 292
 - integrated skin examination, 296
 - patient position—seated then standing, 293–295, 293f–295f
 - patient position—supine then prone, 295–296
 - on face and head, examination of, 343
 - health history, 284–285
 - health promotion and counseling, 301–305
 - physical examination, 126, 291
 - handwashing, 292
 - lighting and equipment, 291
 - patient gown, 292, 292f
 - pink lesions, 314t–315t
 - recording findings, 300
 - special techniques
 - bedbound patient, evaluation of, 298, 299b

- skin self-examination, 296, 297b, 305
- systemic diseases and associated findings, 327t–328t
- vascular and purpuric lesions of, 320t–321t
- Skin cancer, 301
 - epidemiology, 301–302
 - melanoma, 301
 - nonmelanoma, 301
 - prevention, 302
 - sunscreen, use of, 302
 - UV radiation exposure, avoidance of, 302
 - risk factors for, 301, 301b
 - screening, 302–303
- Skin fragility disorder, inherited, 309t
- Skin lesions, 285, 286
 - color, 290–291
 - configuration, 290
 - distribution, 290
 - number, 290
 - primary lesions, 286–290, 306t, 312t
 - bulla, 289, 289f
 - flat spots, 306t–307t
 - fluid-filled spots, 309t
 - macule, 287, 287f, 306t
 - nodule, 288, 288f, 310t
 - papule, 287, 287f, 307t
 - patch, 287, 287f, 307t–308t
 - plaque, 288, 288f, 308t
 - pustule, 288, 288f, 310t
 - raised spots, 307t–308t
 - vesicle, 289, 289f, 309t
 - wheal, 289, 289f, 311t
 - size, 290
 - texture, 290
- Skin tags, 307t, 316t
- Skull, examination of, 343
- Slipped capital femoral epiphysis, 1030
- Small for gestational age (SGA), 951, 951b, 952f

- Small saphenous vein, 565, 565f
- Small testis, 693t
- Smegma, 677
- Smoking, 1138
- Smooth muscle relaxants, for low back pain, 818
- Smooth tongue, 438t
- Snellen eye chart, 365
- SnNOUT mnemonic, 197
- Social and emotional development, in child development
- Social determinants of health (SDOH), 18, 19b, 18f
- Social history. *See* Personal and social history
- Social relationships, 92–93
- Soft palate, 421, 421f
- Solar elastosis, 302, 330t
- Solar lentigo, 302, 312t, 317t, 330t
- Soleus, 814
- Somatic nervous system, 845
- Somatic symptom and related disorders, 272t
- Sore throat. *See* Pharyngitis
- Sounds in abdomen, 670t
 - bowel sounds, 670t
 - bruits, 670t
 - friction rubs, 670t
 - venous hum, 670t
- Spastic diplegias, 1032
- Spastic hemiparesis, 911t
- Specificity of test, 196–197, 196b
- Speech
 - disorders of, 910t
 - in mental status examination, 253–254
- Spermatic cord, 677f, 678, 685
 - abnormalities of, 694t
- Spermatocoele, 694t
- Spheroidal joint, 747, 747f
- Sphygmomanometer, 221–222, 499. *See also* Blood pressure
 - aneroid, 221
 - digital, 222

- manual, 221
- mercury, 221
- Spider angioma, 320t
- Spider vein, 320t
- Spina bifida occulta, 984
- Spinal cord, 241, 843–844, 843f, 844f
 - medulla, 843
 - midbrain, 843
 - pons, 843
- Spinal reflexes, 850
- Spinous process, vertebra, 783, 784f, 785
- Spiritual history, 97–98, 98b
- Spleen, 614f, 615
 - examination of, 641–644
 - palpation, 643, 643f, 644f
 - percussion, 641–642, 642f
- Splenic percussion sign, positive, 642, 642f
- Splenomegaly, 615, 641, 643, 981
 - in adolescent, 1050
- Spondyloarthropathies, 749
- Spontaneous pneumothorax, 474t–475t
- Spontaneous venous pulsations (SVPs), 376, 376b
- SpPIN mnemonic, 197
- Spurling test, 791, 791f
- Squamocolumnar junction, 722
 - in transformation zone, 699, 699f
- Squamous cell carcinoma, 313t, 315t
- Squamous cell carcinoma in situ, 314t
- Stadiometers, 218f, 219b
- Staining of teeth, in children, 1017, 1071t
- Stapes, 397, 397f
- *Staphylococcus aureus*, 835t
- Static finger wiggle test, 366–367, 366f, 367f
- Steatorrhea, 626
- Stenosing tenosynovitis, 777
- Stenotic valve, 496
- Stensen duct, 335, 421

- Steppage gait, [911t](#)
- Stereognosis, [883](#)
- Stereopsis, [358](#)
- Sternal angle, [441](#), [442f](#), [508](#)
- Sternoclavicular joint, [760](#), [760f](#)
- Sternocleidomastoid (SCM) muscle, [337](#), [337f](#), [338f](#), [339f](#), [340](#)
- Stiffness in joints, [751](#)
- Stigmatizing language, [51](#), [51b](#)
- Stomach, [614f](#), [615](#)
- Stomach growling, [635](#)
- Stool
 - acholic, [629](#)
 - black, [663t](#)
 - blood in, [731](#)
 - with red blood, [663t](#)
- Stork bite, [958](#)
- Strabismus, [371](#), [1069t](#)
 - in children, [1009](#)
 - latent, [1009](#)
 - manifest, [1009](#)
- Straight-leg raise test, [197](#)
- Stratum basale, [283](#)
- Stratum corneum, [283](#)
- Stratum spinosum, [283](#)
- Strength tests, shoulder joint, [767](#), [769b–770b](#)
- Streptococcal pharyngitis, [422](#)
 - in children, [1018](#), [1071t](#)
- Streptococcal pneumonia, [184](#)
- Stress incontinence, [629](#), [666t](#), [701](#)
- Striae gravidarum, [1084](#)
- Stridor, [345](#), [454](#), [463](#), [484t](#)
 - acute, [971](#)
 - new-onset, after birth, [969](#)
- Stroke, types of, [918t–919t](#)
- Stroke volume, [498](#)
- Stupor, [253b](#)
- Sturge–Weber syndrome, [958](#)

- Styte, 386t
- Subacromial subdeltoid bursa, 762, 764
- Subclinical hypothyroidism, 349
- Subconjunctival hemorrhage, 363, 382t
- Subcutaneous mass/cyst, 311t
- Subjective information, 79
 - and objective information, 79
- Sublingual salivary glands, 421
- Submandibular gland, 335, 337f, 341, 421, 421f
- Submandibular lymph node, 340, 340f, 343
- Submental lymph node, 340, 340f, 343
- Subscapular bursa, 762
- Subscapularis, 761, 761f, 765
- Substance use disorders, 170, 170b
 - screening for, 170–171, 267
- Subtalar joint, 811
 - testing integrity of, 815, 815f
- Suicide, 263–264
 - screening for risk of, 264
- Summary statement. *See* Problem representation
- Sun damage, signs of, 330t
- Sunscreen, use of, 302
- Superficial fascia, breast, 593
- Superficial inguinal lymph nodes, 566, 566f, 573, 573f
- Superficial phlebitis, 584t–585t
- Superficial temporal artery, 337, 337f
- Superficial vein thrombosis, 584t–585t
- Superficial xerosis, 313t
- Superior mesenteric artery, 563f, 564
- Superior turbinate, 399, 399f
- Superior vena cava, 489, 489f, 492f, 564
- Supernumerary nipples, 593
- Supernumerary teeth, 968
- Supinator, 771, 771f
- Supraclavicular lymph node, 340f, 341, 344, 344f
- Suprapatellar bursa, 803
- Suprapatellar fat pad, 803

- Suprapatellar recess, 803, 806
- Suprapubic pain, 630
- Suprapubic tenderness, in bladder infection, 645
- Supraspinatus, 761, 761f, 765
- Supraspinatus atrophy, 763
- Supraventricular tachycardia (SVT), in infants, 975, 1062t
- Survey of Well-Being of Young Children (SWYC), 938
- Sutures, 961, 961f
- Swan neck deformity, 833t
- Sweat glands, 284
 - apocrine, 284
 - eccrine, 284
- Swelling, 504–505
- Swinging flashlight test, 379, 379f
- Symphysis pubis, 613, 613f, 792
- Syncope, 505, 542t, 857
 - cough, 542t–543t
 - disorders resembling, 544t–545t
 - micturition, 542t–543t
 - vasodepressor, 542t–543t
 - vasovagal, 505, 542t–543t, 856
- Synovial cavity, 745, 746f
- Synovial fluid, 746
- Synovial joints, 745–747, 745b
 - anatomy of, 745–746, 746f
 - types of, 746b
 - condylar joints, 747, 747f
 - hinge joints, 747, 747f
 - spheroidal joint, 747, 747f
- Synovial membrane, 745, 746f
- Syphilis
 - congenital, 1067t
 - screening for, 180–181
- Syphilitic chancre, 719t
- Systemic vascular resistance, 562
- Systole, 493, 494, 494f
- Systolic blood pressure (SBP), 224, 225, 226b, 1184

- Systolic murmurs, [523](#), [525b](#). *See also* Murmur(s)
 - gradations of, [527b](#)
 - late, [525](#), [525b](#)
 - midsystolic, [525](#), [525b](#)
 - pansystolic, [525](#), [525b](#)
- Systolic pressure, [507](#)

T

- Tachypnea, [454](#)
 - in children, [1008](#)
 - in infant, [955](#)
- Tactile fremitus, [456–457](#), [465](#)
- Tail of Spence, [594](#), [594f](#), [601](#)
- Talar tilt test, [815](#), [815f](#)
- Talocrural joint, testing integrity of, [815](#)
- Talus, [811](#)
- Tamoxifen, in breast cancer, [607](#)
- Tamponade, pericardial, [513](#)
- Tandem walking, [880](#), [880f](#)
- Tanning beds, [302](#)
- Tarsal plates, [356](#), [357f](#)
- Teach-back method, [15](#), [16b](#)
- Tear film, [357](#)
- Tearing, excessive, [369](#)
- Techniques of physical examination, [122](#), [124b](#)
 - auscultation, [124b](#)
 - inspection, [124b](#)
 - palpation, [124b](#)
 - percussion, [124b](#)
- Teeth, [436t](#). *See also* Throat and oral cavity
 - abrasion of, [437t](#)
 - adult teeth, [420](#), [420f](#)
 - anatomy, [420](#), [420f](#)
 - attrition of, [437t](#)
 - erosion of, [437t](#)
 - Hutchinson, [437t](#)

- Telogen effluvium, [298](#), [322t](#)
- Temperature
 - in infants, [955–956](#)
 - measurement of, [230–232](#)
 - normal, [230](#)
 - oral, [230–231](#), [230f](#)
 - rectal, [231](#), [231f](#)
 - temporal artery, [232](#), [232f](#)
 - tympanic membrane, [231](#), [232f](#)
- Temporal artery temperature, [230](#), [232](#), [232f](#)
- Temporalis muscle, [757](#), [757f](#)
- Temporal muscles, [757f](#), [758](#)
- Temporomandibular joint (TMJ), [757](#), [757f](#)
 - examination, [758–759](#)
 - inspection, [758](#)
 - palpation, [758](#), [758f](#)
 - range of motion, [758–759](#), [759b](#)
- Tender abdomens, [638](#), [671t–672t](#)
 - abdominal wall tenderness, [671t](#)
 - acute appendicitis, [672t](#)
 - acute cholecystitis, [672t](#)
 - acute diverticulitis, [672t](#)
 - acute pancreatitis, [672t](#)
 - acute pleurisy, [671t](#)
 - acute salpingitis, [671t](#)
 - peritoneal inflammation, tenderness of, [672t](#)
 - visceral tenderness, [671t](#)
- Tender nodes, [345](#)
- Tendinitis, [751](#)
 - Achilles, [813](#), [814](#)
 - bicipital, [831t](#)
 - calcific, [830t](#)
 - posterior tibial, [813](#)
 - rotator cuff, [830t](#)
- Tendon of long head of biceps, [761f](#), [762](#)
- Tendons, [748](#)
- Tenesmus, [626](#)

- Tennis elbow, [772](#)
- Tenosynovitis, [751](#)
 - acute, [835t](#)
 - and thenar space involvement, [835t](#)
- Tenting, [958](#)
- Teres minor, [761](#), [761f](#), [765](#)
- Teriparatide, for osteoporosis, [822](#)
- Terminal hair, [283](#)
- Terry nails, [326t](#)
- Test abduction of thumb, [874](#), [874f](#)
- Test elbow flexion, [872](#), [872f](#)
- Test extension at the knee, [876](#), [876f](#)
- Test flexion at the hip, [875](#), [876f](#)
- Test foot dorsiflexion, [877](#), [877f](#)
- Testicle, painful, [1025](#)
- Testicular cancer, [685](#), [689–690](#)
- Testicular self-examination (TSE), [688](#), [688b](#)
- Testicular torsion, [684](#), [694t](#)
- Testing elbow extension, [872](#), [873f](#)
- Testis, [677f](#), [678](#)
 - abnormalities of, [693t](#)
 - newborn, [982](#)
 - palpation, [684–685](#), [685f](#)
- Testosterone, [679](#)
- Tetanus, [186–187](#), [1078t](#)
- Tetanus, diphtheria, pertussis (Tdap) vaccine, [186–187](#)
- Tetralogy of Fallot, [1074t](#)
- Thenar atrophy, [777](#), [834t](#)
- Thoracic aorta, [563](#), [563f](#)
- Thoracic duct, [565–566](#)
- Thoracic kyphoscoliosis, [481t](#)
- Thoracoabdominal paradox, [971](#)
- Thoracodorsal nerve, [594](#)
- Thorax and lungs
 - anatomy and physiology, [441](#), [442f](#)
 - accessory muscles in neck, [448](#), [449f](#)
 - anatomic descriptors of chest, [447b](#)

- anterior ribs and intercostal spaces, 442f
- breathing, 448
- chest circumference, 444, 444f
- chest findings along vertical axis, 441–443, 442f, 443f
- lungs, fissures, and lobes, 445–447, 445f, 446f
- pleurae, 448
- posterior ribs and intercostal spaces, 443f
- trachea and major bronchi, 447, 447f
- deformities of, 481t
- examination techniques, 454
 - anterior chest, 464–466
 - initial survey of respiration, 454–455
 - posterior chest, 455–463
- health history, 449
 - chest pain, 451–452, 452b
 - cough, 450–451
 - daytime sleepiness and snoring, 453
 - hemoptysis, 451
 - shortness of breath and wheezing, 450
- health promotion and counseling, 467
 - latent tuberculosis, 468–469
 - lung cancer, 467–468
 - obstructive sleep apnea, 469–471
- physical examination, 127, 453–454
- recording findings, 467
- special techniques
 - forced expiratory time, 466
 - fractured rib identification, 466
 - pulmonary function, clinical assessment of, 466
- Thought content, 256
 - abnormalities of, 257b
- Thought, in mental status examination, 255–257
- Thought process, 255
 - variations and abnormalities in, 256b
- 3D depth perception, 358
- Thrills, 512
 - in aortic stenosis, 512

- in children, 974, 974f
- Throat and oral cavity, 419
 - anatomy and physiology
 - gingiva, 419, 419f, 420f
 - mouth, 419–420, 419f, 420f
 - pharynx, 421, 421f
 - teeth, 419f, 420
 - tongue, 420–421, 420f, 421f
 - examination techniques
 - gums and teeth, 425
 - lips and oral mucosa, 424, 424f
 - pharynx, 426–427, 426f
 - roof and floor of mouth, 425
 - tongue, 425–426, 425f, 426f
 - health history, 422
 - gum swelling/bleeding gums, 422
 - hoarseness, 423
 - malodorous breath, 423
 - sore throat, 422
 - health promotion and counseling, 428
 - oral and pharyngeal cancer, 428–429
 - oral health, 428
 - physical examination, 126, 423–424
 - recording findings, 427
- Thromboangiitis obliterans, 580, 586t–587t
- Thrush, 968
 - in infants, 968, 1069t
 - on palate, 433t
- Thumb abduction, testing for, 782, 782f
- Thumb tenosynovitis, testing for, 781, 781f
- Thunderclap headache, 914t–915t
- Thyroglossal duct cysts, 968, 969, 969f
- Thyroid cancer
 - epidemiology of, 349–350
 - risk factors for, 350
 - screening for, 350
- Thyroid cartilage, 339, 339f

- Thyroid dysfunction, 342, 349
 - epidemiology of, 349
 - screening for, 349
 - symptoms and signs of, 351t
- Thyroid eye disease, 377, 385t
- Thyroid gland, 339, 339f, 340
 - diffuse enlargement, 353t
 - examination of
 - goiter, 346, 346f
 - inspection, 346
 - palpation, 346–347, 347f
 - position at rest, 346f
 - size, shape, and consistency, 347
 - multinodular goiter, 353t
 - single nodule, 353t
 - thyroid function evaluation, 342
- Thyroid isthmus, 339f, 340, 346, 347
- Thyrotoxicosis, in children, 1068t
- Tibia, 800, 811, 811f
- Tibial plateau, 800
- Tibial torsion, 985, 1031
- Tibial tubercle, swelling over, 804
- Tibial tuberosity, 801
- Tibiofemoral joints, 801, 804
- Tibiotalar joint, 811, 811f
- Tics, 923t
- Tinea capitis, 323t
 - in children, 1065t
- Tinea corporis, in children, 1065t
- Tinea cruris, 307t
- Tinea versicolor, 306t
- Tinel sign, 782, 782f
- Tinnitus, 401
- Tobacco use
 - assessing readiness to quit, 179b
 - counseling regarding, 179
 - helpful clinician resources, 180b

- history, 94
- screening for, 178–179
- statistics on, 178b
- Toes and soles, abnormalities of
 - callus, 837t
 - corn, 837t
 - hammer toe, 837t
 - ingrown toenail, 837t
 - neuropathic ulcer, 837t
 - plantar wart, 837t
- Tongue, 420–421, 420f, 421f, 438t. *See also* Throat and oral cavity
 - aphthous ulcer, 439t
 - asymmetric protrusion, 425, 425f
 - black hairy, 438t
 - *Candida* infection, 438t
 - carcinoma on, 426, 426f, 439t
 - fissured/furrowed, 438t
 - geographic, 438t, 1017
 - inspection of, 425–426, 425f, 426f
 - leukoplakia, 439t
 - mucous patch of syphilis on, 439t
 - oral hairy leukoplakia, 438t
 - papillae of, 420, 420f
 - smooth, 438t
 - sore, 422, 438t
 - strawberry, 1017
 - undersurface of, 421, 421f
 - varicose veins on, 439t
- Tongue tie, 968
- Tonic pupil, 388t
- Tonsillar fossa, 421
- Tonsillitis, 423, 1018
- Tonsils, 421, 421f
 - in children, 1018
 - large normal, 432t
- Tooth abrasion with notching, 437t
- Tophaceous gout, chronic, 824t–825t, 833t

- Tophi, [414t](#)
- Tori mandibularis, [439t](#)
- Torticollis, congenital, [969](#)
- Torus palatinus, [425](#), [425f](#)
 - in AIDS, [434t](#)
- Trachea, examination of, [345](#)
 - auscultation, [345](#)
 - inspection, [345](#), [345f](#)
 - palpation, [345](#), [345f](#)
- Tracheobronchial tree, [447](#), [447f](#)
- Tragus, [396](#), [396f](#)
- Tramadol, for low back pain, [818](#)
- Transcapillary fluid exchange, [567](#), [567f](#)
- Transformation zone, [699](#), [699f](#)
- Transgender, [91b](#)
 - man, [91b](#)
 - woman, [91b](#)
- Transient hypertension, in children, [1006](#)
- Transient neonatal pustular melanosis, [960b](#)
- Transillumination of scrotal mass, [687](#)
- Transition, [92b](#)
 - relapse, [167b](#)
- Transmitted voice sounds, [463](#), [466](#)
- Transposition of great arteries, [1074t](#)
- Transtheoretical model for behavioral change, [166](#), [167b](#), [167f](#)
 - action, [167b](#)
 - contemplation, [167b](#)
 - maintenance, [167b](#)
 - precontemplation, [167b](#)
 - preparation, [167b](#)
 - relapse, [167b](#)
- Transverse depressions of nail plates, [326t](#)
- Transverse foramen, [783](#), [784f](#)
- Transverse process, vertebra, [783](#), [784f](#)
- Transverse tarsal joint, testing integrity of, [815](#), [815f](#)
- Trapezius, [785](#), [785f](#)
- Traube space, dullness in, [641](#), [642f](#)

- Traumatic flail chest, 481t
- Tremors, 858
 - essential, 858
 - intention, 922
 - and involuntary movements, 922t–923t
 - postural, 922
 - resting (static), 922
- Trendelenburg gait, 795
- Trendelenburg sign, 1031
 - negative, 1031, 1031f
 - positive, 1031, 1031f
- *Treponema pallidum*, 719t
- Triangle of safety, 444
- Triceps, 762, 771
- Triceps reflex, 888, 888f
- Trichiasis, 385t
- Trichomonal vaginitis. *See* Vaginitis, trichomonal
- Tricuspid valve, 491, 492f
- Trigeminal neuralgia, 916t–917t
- Trigger finger, 834t
- Tripod position, 217
- Trochanteric bursa, 794, 797, 797f
- Trochlear groove, 801
- Trochlear nerve (CN IV), 361
- True negative rate, 196b
- True positive rate, 196b
- T score, 820
- Tuberculin skin test (TST), 468
- Tuberculosis, 468
 - active, 468
 - latent
 - epidemiology, 468
 - screening, 469
- Tuberculous epididymitis, 694t
- Tubo-ovarian abscess, 705
- Tug test, 298, 298f, 404
- Tumbling “E’s,” 365

- Tumor of testis, 693t
- Tunica albuginea, 678
- Tunica dartos, 678
- Tunica vaginalis, 677f, 678
- Tuning fork tests, 407–408, 408f
 - Rinne test, 408, 408f
 - Weber test, 408, 408f
- Turbinates, 399, 399f
- Tympanic membrane, 396, 397, 397f
 - abnormalities in, 415t–416t
 - inspection of, 406, 406f
 - normal, 415t
 - perforation of, 415t
 - temperature, 230, 231, 232f
- Tympanosclerosis, 398, 415t
- Tympany, 641

U

- Ugly duckling, 319t
- Ulcerative colitis, 660t
- Ulcers, 290
 - of ankles and feet, 589t
 - aphthous, 422, 439t
 - neuropathic, 837t
 - peptic, 654t–655t
- Ulnar artery, 563, 563f
- Ulnar nerve, 771, 771f, 772, 775f
- Ulnar pulse, palpation of, 580, 580f
- Umbilical hernia, 668t
 - in infants, 980
- Umbilicus, in newborn, 979–980
- Umbo, 397, 397f
- Undescended testicle, 1077t
- Unequal pupils. *See* Anisocoria
- Unidirectional valves, peripheral veins, 564
- Unilateral blindness, 388t

- United States Preventive Services Task Force (USPSTF), 906
- Ureteral colic, 631
- Ureteral pain, 631, 632f
- Urethra, 677, 677f
 - bulges and swelling of, 720t
- Urethral caruncle, 720t
- Urethral meatus, 677, 677f, 683, 697, 697f
- Urethral sphincter
 - external, 616
 - internal, 616
- Urethral strictures, 683
- Urethritis, 683
 - assessment of, 715f
 - causes of, 715
- Urge incontinence, 666t
- Urgency, 630
- Urinary bladder, 615, 616
 - examination of, 645
- Urinary frequency, 630, 664t
- Urinary incontinence, 630–631
 - functional, 631, 667t
 - medications and, 667t
 - mixed, 631
 - overflow, 631, 667t
 - secondary to medications, 667t
 - stress, 631, 666t
 - urge, 631, 666t
- Urination, painful, 630
- Urine, dark, 628
- Urogenital diaphragm, 700f, 701
- Urogenital (levator) hiatus, 701
- Urticaria, 289, 289f, 311t
 - in children, 1065t
- U.S. Preventive Services Task Force (USPSTF), 349, 381, 538
 - on BP screening, 237
 - on breast cancer screening, 607
 - on cervical cancer screening, 717, 717b

- on colorectal cancer screening, [653](#), [653b](#)
- on lung cancer screening, [468](#)
- on osteoporosis screening, [820](#)
- on skin cancer, [302](#), [303](#)
- on vitamin D and calcium supplementation, [821](#)
- Uterine cavity, [699](#), [700f](#)
- Uterine enlargement, [713](#)
- Uterine walls
 - endometrium, [699](#)
 - myometrium, [699](#)
 - perimetrium, [699](#)
- Uterus, [615](#), [698](#), [698f](#)
 - abnormalities of, [725t](#)
 - anatomy of, [699](#), [699f](#)
 - myomas of, [725t](#)
 - positions of, [724t](#)
 - prolapse of, [725t](#)
 - retroflexion of, [724t](#)
 - retroversion of, [724t](#)
- UV-related eye injuries, [381](#)

V

- Vaccine-preventable diseases, [1078t](#)–[1079t](#)
- Vaccines, [168](#)–[169](#). *See also* Immunizations
 - hepatitis A, [650](#)
 - hepatitis B, [650](#), [651b](#)
 - herpes zoster, [186](#)
 - pneumococcal, [184](#)–[185](#), [185b](#)
 - varicella, [186](#)
- Vagina
 - anatomy of, [698](#), [698f](#)
 - bulges and swelling of, [720t](#)
 - inspection of, [711](#)
- Vaginal discharge, [705](#), [711](#), [721t](#)
- Vaginal fornix, [698](#), [698f](#)
- Vaginal specula, [707](#)–[708](#), [707f](#)

- Graves specula, 707, 707f
- insertion of, 709, 709f, 710f
- Pedersen speculum, 707, 707f
- Vaginitis, 1150
 - atrophic, 703, 1142
 - candidal, 721t
 - trichomonal, 721t
- Valgus stress test, 808b
- Validity of diagnostic tests, 196–201
 - likelihood ratio, 199–200, 200b
 - predictive values, 197
 - prevalence of disease, 197–199, 198b
 - sensitivity and specificity, 196–197, 196b
 - 2 × 2 table, 196, 196b
- Valsalva maneuver, 460, 528–529, 714
- Valves of Houston, 730
- Vancomycin-resistant enterococcus (VRE), 122
- Vaping, 178b
- Varenicline, for tobacco cessation, 179
- Varicella, in infant, 1078t
- Varicella vaccine (VAR), 186
- Varicocele, 687, 694t
- Varicose veins, 575, 575f
 - tongue, 439t
- Varus stress test, 808b
- Vasa vasorum, 562
- Vascular dementia, 264, 266b
- Vas deferens, 677f, 678
- Vasodepressor syncope, 542t–543t
- Vasovagal syncope, 542t–543t, 856
- Vaulting, 795
- Veins
 - anatomy and physiology, 564–565
 - deep veins of leg, 565, 565f
 - superficial veins of leg, 565, 565f
- Vellus hair, 283
- Venereal wart, 719t

- Venous capillary pressure, [567](#)
- Venous hum, [556t](#), [670t](#), [1022](#), [1022f](#)
- Venous insufficiency, chronic, [575](#), [583t](#), [584t–585t](#), [588t](#), [589t](#)
- Venous thromboembolism (VTE), [574](#)
- Ventral hernias, [648–649](#), [668t](#)
- Ventricular impulses, variations and abnormalities of, [547t](#)
- Ventricular septal defect, [1074t](#)
- Ventricular tachycardia, [503](#)
- Venules, [564](#)
- Vernix caseosa, [957](#)
- Verruca plana, [1064t](#)
- Verruca vulgaris, [1064t](#)
- Vertebral line, [444](#), [444f](#)
- Vertebral spine
 - anatomy of, [783–785](#)
 - cervical and lumbar vertebrae, [784f](#)
 - muscles of back, [785](#), [785f](#)
 - examination, [785](#)
 - inspection, [786](#), [787f](#)
 - palpation, [788](#)
 - range of motion, [788–791](#)
 - special maneuver, [791](#), [791f](#)
- Vertebral tenderness, [788](#)
- Vertigo, [402](#), [413t](#)
 - central, [413t](#)
 - peripheral, [413t](#)
- Vesicle, [289](#), [289f](#), [309t](#)
- Vesicular breath sounds, [460](#)
- Vestibular migraine, [402](#)
- Vestibular system, [398–399](#)
- Vestibule, [399](#), [399f](#), [697](#), [697f](#)
- Vestibulocochlear nerve (CN VIII), [397f](#), [398](#)
- Viral hepatitis, [649–651](#)
 - hepatitis A, [649–650](#)
 - hepatitis B, [650](#)
 - hepatitis C, [651](#)
- Viral pneumonia, [476t](#)

- Viral rhinitis, 410
- Virchow's node, 344
- Visceral bias, 145b
- Visceral pain, 619, 620f
- Visceral pleura, 448
- Visceral tenderness, 671t
- Visual acuity
 - in children, 1009–1010, 1009b, 1010f
 - examination of, 365–366
- Visual Analog Scale (VAS), 234
- Visual field defects, 384t
 - bitemporal hemianopsia, 384t
 - blind right eye, 384t
 - homonymous left superior quadrantic defect, 384t
 - horizontal defect, 384t
 - left homonymous hemianopsia, 384t
- Visual fields, 358, 358f
 - blind spot, 358, 358f
 - defects, 366, 366f, 367f
 - anterior pathway defects, 366
 - posterior pathway defects, 366
 - examination of, 366, 1010
 - static finger wiggle test, 366–367, 366f, 367f
 - stereopsis, 358
- Visual impairment, 380–381
 - causes of, 381
 - defined, 380
 - examination for, 381
- Visual loss, 362–363
- Visual pathways, 358–359, 359f
 - pupillary reactions, 359
 - light reaction, 359, 359f
 - near reaction, 359, 359f
- Vital signs, 220
 - blood pressure, 220–228
 - heart rate, 229
 - in infants, 954–956

- in physical examination, 126
- respiratory rate, 229
- temperature, 230–232
- Vitamin D supplements, 821, 822
- Vitiligo, 290, 307t
- Vitreous chamber, eye, 357
- Vitreous floaters, 363, 377
- Vitreous humor, 357
- Voiding, 616
- Volume overload, 498
- Voluntary guarding, 637
 - and involuntary guarding, 637
- Vomiting, 624
- Vulnerable adult
 - definition of, 172
 - screening for, 172
 - statistics about, 171b
- Vulva
 - anatomy of, 697–698, 697f, 698f
 - bulges and swelling of, 720t
 - lesions of, 719t
- Vulvovaginal symptoms, 705

W

- Waddling gait, 795
- Warts, 313t
- Weakness, 212
 - in health history, 212
- Weaver's bottom, 797
- Weber test, 408, 408f
- Weight
 - classification of, by BMI, 170b
 - in general survey, 217–220
 - measurement of, 218, 218f, 219b
 - unhealthy, 169b
- Weight change

- in health history, 212–213
- rapid changes, 212
- significant weight loss, 213
- weight gain, 213
- Weight loss, 213
 - causes of, 213, 217
 - counseling guidelines for, 172–174
 - defined, 213
 - with high food intake, 213
 - steps to promote optimal weight, 173b
 - strategies for, 174b
 - USPSTF behavioral interventions for, 172, 173b
- Wharton ducts, 421
- Wheals, 289, 289f, 311t
- Wheelchair bound patient, physical examination of, 130
- Wheezes, 450, 462, 462b, 483t
 - in children, 1020
 - in infants, 973
- Whispered pectoriloquy, 463
- Whispered voice test, 406, 407b, 866, 1013
- White coat hypertension, 227, 1006
- Whooping cough. *See* Pertussis
- Woman Abuse Screening Tool (WAST), 172
- Women who have sex with women (WSW), 182
- Wong-Baker FACES Pain Rating Scale, 234–235, 234f
- Working diagnosis, 137, 144
- World Health Organization (WHO), 952, 953
 - bone density criteria, 820, 820b
- Wrinkles, 330t
- Wrist and hand joints
 - anatomy of, 773–775, 774f
 - innervation, 775, 775f
 - joints, 774, 774f
 - muscles, 774, 775
 - soft tissue structures, 775
 - examination, 776
 - hand grip strength, 781, 781f

- inspection, [776–777](#)
- nerve entrapment neuropathy, tests for, [782–783](#), [782f](#)
- palpation, [777–778](#), [777f](#), [778f](#)
- range of motion, [779–781](#)
- thumb tenosynovitis, testing for, [781](#), [781f](#)
- Wry neck, [969](#)

X

- Xanthelasma, [386t](#)
- Xerostomia, [625](#)
- Xiphoid process, [614f](#), [615](#)

Z

- Zenker diverticulum, [625](#)
- Zollinger–Ellison syndrome, [661t](#)
- Zonule fibers, [357](#)
- Z score, [820](#)